SIXTH EDITION

ESSENTIALS OF

General Surgery and Surgical Specialties

Peter F. Lawrence



 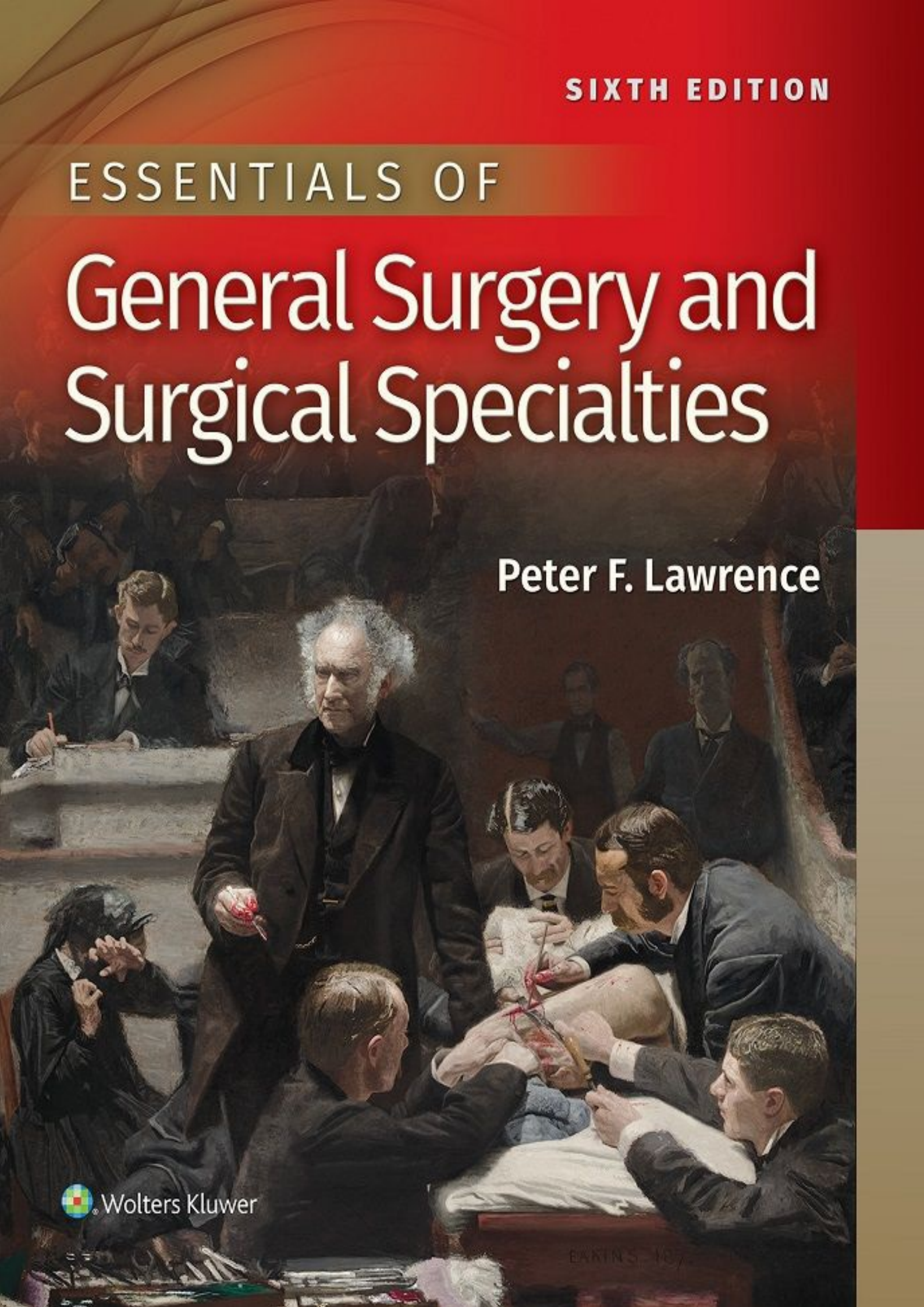  Wolters Kluwer

Essentials of General Surgery and Surgical Specialties

About the Cover:

Portrait of Dr. Samuel D. Gross (The Gross Clinic)

Thomas Eakins

Oil on canvas, 1875

8 feet × 6 feet 6 inches (243.8 × 198.1 cm)

Philadelphia Museum of Art: Gift of the Alumni Association to Jefferson Medical College in 1878 and purchased by the Pennsylvania Academy of the Fine Arts and the Philadelphia Museum of Art in 2007 with the generous support of more than 3,600 donors (accession number 2007-1-1).

Essentials of General Surgery and Surgical Specialties

SIXTH EDITION

Senior Editor

PETER F. LAWRENCE, MD

Chief of Vascular and Endovascular Surgery
Wiley Barker Chair in Vascular Surgery
Director, Gonda (Goldschmied) Vascular Center
David Geffen School of Medicine at UCLA
Los Angeles, California

Editors

JESSICA BETH O'CONNELL, MD

Associate Clinical Professor
Department of Surgery, Division of Vascular Surgery
University of California, Los Angeles
Deputy Director, Surgical and Perioperative Careline
Co-Chief Vascular Surgery Service
Greater Los Angeles VA Healthcare System
Los Angeles, California

MATTHEW R. SMEDS, MD

Division Chief, Vascular and Endovascular Surgery
Program Director, Vascular Surgery Training Programs
Associate Professor, Department of Surgery
Saint Louis University Hospital
St. Louis, Missouri



Philadelphia • Baltimore • New York • London
Buenos Aires • Hong Kong • Sydney • Tokyo

Acquisitions Editor: Matt Hauber
Development Editor: Andrea Vosburgh, Robyn Alvarez
Editorial Coordinator: Emily Buccieri
Marketing Manager: Shauna Kelley
Production Project Manager: Kim Cox
Design Team—Lead: Stephen Druding
Manufacturing Coordinator: Margie Orzech
Prepress Vendor: S4Carlisle Publishing Services

Sixth edition

Copyright © 2019 Wolters Kluwer.

Copyright © 2013, 2006 Lippincott Williams & Wilkins, a Wolters Kluwer business. All rights reserved. This book is protected by copyright. No part of this book may be reproduced or transmitted in any form or by any means, including as photocopies or scanned-in or other electronic copies, or utilized by any information storage and retrieval system without written permission from the copyright owner, except for brief quotations embodied in critical articles and reviews. Materials appearing in this book prepared by individuals as part of their official duties as U.S. government employees are not covered by the above-mentioned copyright. To request permission, please contact Wolters Kluwer at Two Commerce Square, 2001 Market Street, Philadelphia, PA 19103, via email at permissions@lww.com, or via our website at lww.com (products and services).

9 8 7 6 5 4 3 2 1

Printed in China

Library of Congress Cataloging-in-Publication Data

Names: Lawrence, Peter F, editor. | Smeds, Matt (Matthew), editor. | O'Connell, Jessica Beth, editor.
Title: Essentials of general surgery and surgical specialties / senioreditor, Peter F. Lawrence; editors, Matt Smeds, Jessica Beth O'Connell.
Other titles: Essentials of general surgery.
Description: Sixth edition. | Philadelphia: Wolters Kluwer Health, [2019] | Includes index. | Formerly known as: Essentials of general surgery.
Identifiers: LCCN 2018039787 | eISBN: 9781496351050
Subjects: | MESH: Surgical Procedures, Operative
Classification: LCC RD31 | NLM WO 500 | DDC 617—dc23 LC record available at <https://lcn.loc.gov/2018039787>

This work is provided “as is,” and the publisher disclaims any and all warranties, express or implied, including any warranties as to accuracy, comprehensiveness, or currency of the content of this work.

This work is no substitute for individual patient assessment based upon healthcare professionals’ examination of each patient and consideration of, among other things, age, weight, gender, current or prior medical conditions, medication history, laboratory data, and other factors unique to the patient. The publisher does not provide medical advice or guidance and this work is merely a reference tool. Healthcare professionals, and not the publisher, are solely responsible for the use of this work, including all medical judgments, and for any resulting diagnosis and treatments.

Given continuous, rapid advances in medical science and health information, independent professional verification of medical diagnoses,

indications, appropriate pharmaceutical selections and dosages, and treatment options should be made and healthcare professionals should consult a variety of sources. When prescribing medication, healthcare professionals are advised to consult the product information sheet (the manufacturer's package insert) accompanying each drug to verify, among other things, conditions of use, warnings, and side effects and identify any changes in dosage schedule or contraindications, particularly if the medication to be administered is new, infrequently used or has a narrow therapeutic range. To the maximum extent permitted under applicable law, no responsibility is assumed by the publisher for any injury and/or damage to persons or property, as a matter of products liability, negligence law or otherwise, or from any reference to or use by any person of this work.

shop.lww.com

Preface

This textbook was written to address the question: “What do *all* medical students need to know about surgery to be effective clinicians in their chosen fields?” The third year of medical school, which focuses on basic clinical training, is the foundation for most physicians’ clinical training. In surgery, because of the length of time needed to completely train surgeons, surgical residents remain “students” for 3 to 9 years beyond medical school. As a result of this extensive training period, at most medical schools, resident training, rather than student education, makes up the bulk of their educational efforts. To address this issue, *Essentials of General Surgery* is devoted exclusively to medical students.

NOT JUST FOR SURGEONS

This textbook was produced for medical students who are *not planning a surgical career*. We believe that all physicians need to have a fundamental understanding of the options provided by surgery to be competent clinicians. Rather than using traditional textbook-writing techniques, the editors and authors of this textbook, many of whom are members of the Association for Surgical Education, have conducted extensive research to define the content and skills needed for an optimal medical education program in surgery. Somewhat surprisingly, there has been consensus among practicing surgeons and internists (and even psychiatrists!) about the knowledge and skills in surgery needed by all physicians, and the information from this research has become the basis for this textbook.

SIXTH EDITION ENHANCEMENTS

The sixth edition of this textbook has continued the approach that has resulted in its use by many medical students in the United States, Canada, and throughout the world:

1. This edition has been extensively revised to provide the most current and up-to-date information on all fields of surgery, including general surgery and surgical specialties.
2. Our authors are surgeons or surgical educators devoted to teaching medical students, and so they understand the appropriate depth of knowledge for a third-year student to master.
3. We do not attempt to provide an encyclopedia of surgery. We include only information that students need to know—and explain it well.
4. We intentionally limit the length of each section so that it can be read during the surgery clerkship.
5. Through sample written exam questions, with explanations as to why the correct answer is the best one, and with links to the text, we provide numerous opportunities to practice test taking. We believe that this approach best prepares students to score highly on the National Board of Medical Examiners surgery exam. We have also provided your instructors with different oral and written exam questions, linked to this textbook, so that an exam can be prepared specifically for you, on the basis of your medical school curriculum. And if you use this textbook to prepare, you should do well on either an oral or a

written exam.

SUCCESS!

You are entering the most exciting and dynamic phase of your professional life. This textbook is designed to help you achieve your goal of becoming an adept clinician and developing lifelong learning skills. It will also help you get into the residency of your choice. Best wishes for success in your endeavor.

Acknowledgments

Many members of the Association for Surgical Education (ASE) provided advice and expertise in starting the first edition of this project nearly 30 years ago. Since that time, ASE members have volunteered to assist in writing chapters and editing the textbook. We would also like to extend our thanks to Gabriela Flores, our staff editor, who coordinated the writing and revision of all chapters in this textbook, as well as all of the editors at Wolters Kluwer, our publisher.

Contributors

Gina L. Adrales, MD, MPH

Associate Professor

Department of Surgery

Johns Hopkins University School of Medicine

Chief, Division of Minimally Invasive Surgery

Department of Surgery

Johns Hopkins Hospital

Baltimore, Maryland

James B. Alexander, MD

Professor

Department of Surgery

Sidney Kimmel Medical College of

Jefferson University

Associate Dean, Regional Medical Campus

Office of Undergraduate Medical Education

Atlantic Health System

Morristown, New Jersey

Adnan Alseidi, MD

HPB Fellowship Director,

Associate PD for General Surgery

HPB and Endocrine Surgery

Virginia Mason Medical Center

Seattle, Washington

Kwame S. Amankwah, MD, MSc

Professor

Department of Surgery, Cell and

Developmental Biology

Division of Vascular Surgery

Upstate Medical University

Chief, Interventional Radiology

Department of Radiology

Veterans Affairs Upstate Healthcare Network

Syracuse, New York

Rahul J. Anand, MD

Associate Professor and Residency
Program Director
Department of Surgery
Virginia Commonwealth University
Richmond, Virginia

Anthony Baldea, MD

Assistant Professor, Burn Medical Director
Department of Surgery
Loyola University Medical Center
Maywood, Illinois

Zachary M. Bauman, DO

Assistant Professor
Department of Surgery
University of Nebraska Medical Center
Omaha, Nebraska

Peyman Benharash, MD

Associate Professor
Department of Cardiothoracic Surgery
University of California, Los Angeles
Associate Professor of Surgery and Bioengineering
Department of Cardiac Surgery
UCLA Ronald Reagan Medical Center
Los Angeles, California

Gerald S. Berke, MD

Professor and Chair Emeritus
Director UCLA Voice Center
UCLA Head and Neck Surgery
University of California, Los Angeles
Director, UCLA Voice Center, Attending Physician
UCLA Head and Neck Surgery
UCLA Medical Center
Los Angeles, California

H. Scott Bjerke, MD, MBA

Clinical Professor of Surgery
Department of Surgery
Western Michigan University School of Medicine
Staff Trauma & Surgical Critical Care Surgeon
Trauma & Surgical Critical Care
Bronson Methodist Hospital
Kalamazoo, Michigan

Gaétan Brochu, BSc, MD

Associate Professor
Department of Surgery
Université Laval
Surgeon
Department of Surgery
CHUL CHU de Québec
Quebec City, Quebec, Canada

Melissa E. Brunsvold, MD

Associate Professor
Department of Surgery
Medical Director
Surgical Intensive Care Unit
University of Minnesota
Minneapolis, Minnesota

Andreana Butter, MSc, MD

Associate Professor and Associate Director of
Surgical Education
Department of Surgery
Western University
Pediatric Surgeon
Division of Pediatric Surgery
Children's Hospital, London Health Sciences Centre
London, Ontario, Canada

Jeannette M. Capella, MD, MEd

Acute Care Surgeon
Department of Surgery
The Iowa Clinic

Des Moines, Iowa

Anthony G. Charles, MD, MPH

Professor

Department of Surgery

University of North Carolina

Chief, Trauma, Critical Care and Acute Care Surgery

Department of Surgery

University of North Carolina Medical Center

Chapel Hill, North Carolina

Jesse Clanton, MD

Assistant Professor

Department of Surgery

West Virginia University Charleston Division

Vice Chief

Department of Surgery

Charleston Area Medical Center

Charleston, West Virginia

Clairice Cooper, MD

Assistant Professor

Department of Surgery

University of Buffalo

Staff Surgeon

Department of Surgery

Division of Trauma and Critical Care

Erie County Medical Center

Buffalo, New York

Annesley W. Copeland, MD

Associate Professor and Clerkship Director

Department of Surgery

Uniformed Services University of the Health Sciences School of Medicine

Attending Surgeon

Department of Surgery

Walter Reed National Military Medical Center

Bethesda, Maryland

Gail A. M. Cresci, PhD, RDN

Assistant Professor
Department of Medicine
Cleveland Clinic Lerner College of Medicine of Case Western Reserve University
Staff
Department of Pediatric Gastroenterology
Pediatric Institute
Department of Inflammation and Immunity
Lerner Research Institute
Department of Gastroenterology, Hepatology and Nutrition
Digestive Disease and Surgery Institute
Cleveland Clinic
Cleveland, Ohio

Brian J. Daley, MD, MBA

Professor
Department of Surgery
University of Tennessee Health Science Center at Knoxville
Chief
Division of Trauma and Critical Care
Department of Surgery
University of Tennessee Medical Center
Knoxville, Tennessee

Steven J. Eskind, MD

Assistant Professor
Department of Surgery
Vanderbilt University
Staff Surgeon
Department of Surgery
Nashville Veterans Administration Hospital
Nashville, Tennessee

Charity Evans, MD, MHCM

Associate Professor
Department of Surgery
Associate Professor of Surgery
Department of General Surgery
University of Nebraska Medical Center
Omaha, Nebraska

Gregory R. D. Evans, MD

Professor of Plastic Surgery and Bioengineering and Founding Chairman
Department of Plastic Surgery
University of California, Irvine
Orange, California

Amy R. Evenson, MD, MPH

Assistant Professor
Department of Surgery
Harvard Medical School
Surgical Director, Kidney Transplant Program
Director, Transplant Fellowship Program
Department of Surgery
Beth Israel Deaconess Medical Center
Boston, Massachusetts

Abbey L. Fingeret, MD

Assistant Professor
Department of Surgery
University of Nebraska Medical Center
Omaha, Nebraska

Shannon Fraser, MSc

Associate Professor
Department of Surgery
McGill University
Chief, Division of General Surgery
Department of Surgery
Jewish General Hospital
Montreal, Quebec, Canada

Gregory J. Gallina, MD

Interim Chief
Division of Colon and Rectal Surgery
Hackensack University Medical Center
Hackensack, New Jersey

Nancy L. Gantt, MD

Professor
Department of Surgery

Northeast Ohio Medical University
Rootstown, Ohio
Co-Medical Director
Joanie Abdu Comprehensive Breast Care Center
Associate Director, Surgical Education
Department of Surgery
Mercy St. Elizabeth Youngstown Hospital
Youngstown, Ohio

Arundhati Ghosh, MD

Assistant Professor
Department of Surgery
Harvard Medical School
Boston, Massachusetts
Surgery Curriculum Director
Harvard Cambridge Integrated Clerkship
Cambridge Health Alliance
Cambridge, Massachusetts

Thomas L. Gillespie, MD

Professor
Department of Surgery
Creighton University School of Medicine, Phoenix Regional Campus
Staff Surgeon
Department of General and Trauma Surgery
Saint Joseph's Hospital and Medical Center
Phoenix, Arizona

Gregory A. Greco, DO

Chairman, Division of Plastic Surgery
General Surgery Program Director
Monmouth Medical Center
Long Branch, New Jersey
Clinical Assistant Professor
Department of Surgery
Rutgers-Robert Wood Johnson Medical School
New Brunswick, New Jersey

Gary Randall Green, MO, MBA, JO

Associate Professor of Surgery

Chief of Cardiac Surgery
Cardiothoracic Surgery
SUNY Upstate Medical University
Syracuse, New York

James Gregory, MD

Associate Professor of Surgery
Geisinger Commonwealth School of Medicine
Scranton, Pennsylvania
Associate
Trauma/Acute Care Surgery
Geisinger Medical Center
Danville, Pennsylvania

Forrest D. Griffen, MD

Clinical Professor
Department of Surgery
Louisiana State University Health Sciences Center Shreveport
Active Staff
Department of Surgery
University Hospital
Shreveport, Louisiana

Sean Patrick Harbison, MD, MEd

Professor
Department of Surgery
University of Pennsylvania
Chief
Division of General Surgery
Penn Presbyterian Medical Center
Philadelphia, Pennsylvania

Imran Hassan, MD

Clinical Associate Professor
Department of Surgery
University of Iowa Healthcare
Attending Surgeon
Department of Surgery
University of Iowa Hospitals and Clinic
Iowa City, Iowa

O. Joe Hines, MD

Professor

Division of General Surgery

David Geffen School of Medicine at UCLA

Chief

Division of General Surgery

Ronald Reagan University Medical Center

Los Angeles, California

Juliet Georgia Holder-Haynes, MD

Assistant Professor

Department of Surgery

Baylor College of Medicine

Houston, Texas

Michael Hulme, PhD

Assistant Professor

Department of General Surgery

Wake Forest School of Medicine

Director of Surgical Education

Department of General Surgery

Wake Forest Baptist Medical Center

Winston Salem, North Carolina

Jared M. Huston, MD

Assistant Professor of Surgery and Science Education

Department of Surgery and Science Education

Donald and Barbara Zucker School of Medicine at Hofstra/Northwell

Manhasset, New York

Joseph Iocono, MD, MBA

Professor

Division of Pediatric Surgery

University of Kentucky

Lexington, Kentucky

Benjamin C. James, MD, MS

Assistant Professor

Department of Surgery

Harvard Medical School
Chief, Section of Endocrine Surgery
Department of Surgery
Beth Israel Deaconess Medical Center
Boston, Massachusetts

Ted A. James, MD

Associate Professor
Department of Surgery
Harvard Medical School
Chief of Breast Surgical Oncology
Department of Breast Surgery
Beth Israel Deaconess Medical Center
Boston, Massachusetts

Enjae Jung, MD

Assistant Professor
Department of Surgery
Oregon Health & Science University
Portland, Oregon

Adam Kabaker, MD

Associate Professor
Department of Surgery
Loyola University Medical Center
Maywood, Illinois

Isaac Yi Kim, MD, PhD, MBA

Professor
Surgery/Division of Urology
Rutgers Robert Wood Johnson Medical School and Rutgers Cancer Institute of New Jersey
New Brunswick, New Jersey

Chad A. Lagrange, MD

Associate Professor and Chief
Department of Surgery, Division of Urology
University of Nebraska Medical Center
Omaha, Nebraska

Tiffany Lasky, MD

Professor and Division Director
Department of Surgery, Acute Care Surgery
East Tennessee State University
Medical Director
Acute Care Surgery Trauma and Surgical Critical Care
Ballad Holston Valley Medical Center
Kingsport, Tennessee

James N. Lau, MD, MHPE

Clinical Professor
Department of Surgery
Stanford University School of Medicine
Stanford, California

Jong Lee, MD

Professor
Department of Surgery
University of Texas Medical Branch
Medical Director, Burn Intensive Care Unit
Shriners Hospitals for Children-Galveston
Galveston, Texas

Seung Ah Lee, MD

Resident
Department of Plastic Surgery
University of California, Irvine
UCI Medical Center
Orange, California

Brian Lewis, MD

Professor
Department of Surgery
Medical College of Wisconsin
Professor
Department of Surgery
Froedtert Hospital
Milwaukee, Wisconsin

Dan C. Little, MD

Associate Professor of Surgery

Department of Surgery
Texas A&M College of Medicine
Surgeon in Chief
Baylor Scott and White Health McLane Children's Hospital
Temple, Texas

Frederick A. Luchette, MD, MSc

Vice Chair of VA Affairs, Professor
Department of Surgery
Stritch School of Medicine, Loyola University of Chicago
Maywood, Illinois
Chief of Surgical Services
Edward Hines Jr. Veterans Medical Center
Hines, Illinois

Tananchai A. Lucktong, MD

Associate Professor
Department of Surgery
Virginia Tech Carilion School of Medicine
Roanoke, Virginia

Felix Lui, MD

Associate Professor
Department of Surgery
Yale School of Medicine
Attending Surgeon
Department of Surgery
Yale New Haven Hospital
New Haven, Connecticut

Jay M. MacGregor, MD

Director of Surgical Education
Department of Surgery
University of North Dakota School of Medicine and Health Sciences
Grand Forks, North Dakota

James A. McCoy, MD

Clinical Professor
Medical Education and Surgery
Morehouse School of Medicine

Grady Memorial Hospital
Atlanta, Georgia

Jonathan Meisel, MD

Assistant Professor of Surgery and Pediatrics
Department of Surgery
Emory University
Department of Surgery
Egleston Children's Hospital
Children's Healthcare of Atlanta
Atlanta, Georgia

John D. Mellinger, MD

Professor of Surgery
Southern Illinois University School of Medicine
Chair of General Surgery
Department of Surgery
Southern Illinois University
Springfield, Illinois

Demetri J. Merianos, MD

Assistant Professor
Department of Surgery
Weill Cornell Medical College
New York Presbyterian Weill Cornell Medical Center
New York, New York

Hollis W. Merrick III, MD

Professor Emeritus
Department of Surgery
University of Toledo College of Medicine
Toledo, Ohio

Jesse Moore, MD

Associate Professor
Department of Surgery
Larner College of Medicine
University of Vermont
Attending Colon and Rectal Surgeon
Department of Surgery

University of Vermont Medical Center
Burlington, Vermont

John J. Murnagham, MD, MSc, MA

Associate Professor
Department of Surgery
University of Toronto
Medical Director
Holland Orthopaedic and Arthritic Centre, Sunnybrook Health Sciences Centre
Toronto, Ontario, Canada

James M. Nottingham, MD

Professor
Department of Surgery
University of South Carolina School of Medicine
Program Director of General Surgery Residency
Department of Surgery
Palmetto Health Richland
Columbia, South Carolina

Roman Nowygrod, MD

Director, Surgery Student Education
Professor
Department of Surgery
New York, New York
Attending Surgeon
Department of Surgery
Columbia University Medical Center
New York, New York

Jessica Beth O'Connell, MD

Associate Clinical Professor
Department of Surgery, Division of Vascular Surgery
University of California, Los Angeles
Deputy Director, Surgical and Perioperative Careline
Co-Chief Vascular Surgery Service
Greater Los Angeles VA Healthcare System
Los Angeles, California

Uretz J. Oliphant, MD

Clinical Professor and Head
Department of Surgery and Medicine
University of Illinois College of Medicine
Urbana, Illinois
Attending Physician
Department of Surgery
Carle Foundation Hospital
Urbana, Illinois

John T. Paige, MD

Professor of Clinical Surgery
Department of Surgery
LSU Health New Orleans School of Medicine
New Orleans, Louisiana

Tina Palmieri, MD

Professor
Department of Surgery
University of California, Davis
Assistant Chief of Burns
Burn Surgery
Shriners Hospitals for Children Northern California
Sacramento, California

Ho H. Phan, MD

Associate Professor
Department of Surgery
University of California, Davis
Sacramento, California

Timothy A. Pritts, MD, PhD

Professor
Department of Surgery
University of Cincinnati
Chief, Section of General Surgery
Department of Surgery
University of Cincinnati Medical Center
Cincinnati, Ohio

Megan M. Rapp, MD

Clerkship Director
Department of Surgery
Geisinger Commonwealth School of Medicine
Scranton, Pennsylvania
Associate in Acute Care Surgery
General Surgery
Geisinger Medical Center
Danville, Pennsylvania

Hadley E. Ritter, MD

Assistant Professor Clinical Surgery
Assistant Dean Medical Student Education
Department of Surgery
Indiana University
Indianapolis, Indiana
Vice Chair Surgery Section
Department of Surgery
IU Health North Hospital
Carmel, Indiana

Zafar Sayed, MD

Assistant Professor
Department of Otolaryngology-Head and
Neck Surgery
University of Nebraska Medical Center
Omaha, Nebraska

Sajani Shah, MD

Chief, Assistant Professor
Department of Surgery
Tufts Medical Center
Boston, Massachusetts

Irina Shakhnovich, MD, RPVI

Staff Vascular Surgeon
Vascular Institute
Gundersen Health System
Surgical and Procedural Block Leader, La Crosse Site Director
University of Wisconsin School of Medicine and
Public Health

La Crosse, Wisconsin

Saad Shebrain, MBBCh, MMM

Program Director, Associate Professor

Department of Surgery

Western Michigan University Homer Stryker MD School of Medicine

General Surgeon, Minimally Invasive Surgery

Department of Surgery

Bronson Methodist Hospital

Kalamazoo, Michigan

Timothy R. Shope, MD

Associate Professor

Department of Surgery

Georgetown University

Chief, Division of Bariatric Surgery

Department of Surgery

MedStar Washington Hospital Center

Washington, District of Columbia

Justin Siebler, MD

Associate Professor

Department of Orthopaedic Surgery and Rehabilitation

University of Nebraska Medical Center

Chief of Orthopaedic Trauma

Department of Orthopaedic Surgery and Rehabilitation

Nebraska Medicine

Omaha, Nebraska

Rachel L. Slotcavage, MD

Assistant Professor

Department of Surgery

Department of Internal Medicine

Division of Endocrinology and Metabolism

University of Arkansas for Medical Sciences

Little Rock, Arkansas

Matthew R. Smeds, MD

Division Chief, Vascular and Endovascular Surgery

Program Director, Vascular Surgery Training Programs

Associate Professor, Department of Surgery
Saint Louis University Hospital
St. Louis, Missouri

Mary R. Smith, MD

Professor Emerita
Department of Medicine and Pathology
University of Toledo College of Medicine and Life Sciences
Medical Director Coagulation Laboratory
Department of Pathology
University of Toledo Medical Center
Toledo, Ohio

Meredith J. Sorensen, MD, MS

Assistant Professor
Department of Surgery
Dartmouth-Hitchcock Medical Center
One Medical Center Drive
Lebanon, New Hampshire

Emily Speer, MD

Full Time Faculty
Department of Surgery
Saint Joseph Hospital
Associate Professor
Department of Surgery
National Jewish Hospital
Denver, Colorado

Hayden W. Stagg, MD

Clinical Assistant Professor
Department of Surgery
Texas A&M College of Medicine
Pediatric Surgeon
Department of Surgery
Baylor, Scott & White Health
Temple, Texas

Nicole A. Stassen, MD, FCCM

Professor

Department of Surgery
University of Rochester
Director
Kessler Family Burn Trauma Intensive Care Unit
Department of Surgery
Strong Memorial Hospital
Rochester, New York

Christopher Steffes, MD

Assistant Dean for Clinical Education/Professor of Surgery
Wayne State University School of Medicine
Senior Surgeon
Department of Surgery
Henry Ford Health Systems
Detroit, Michigan

Michael J. Sweeney, MD, MBA

Associate Professor
Department of Education
Director
Department of Surgery, Clinical Sciences
Florida State University College of Medicine
Associate Professor, Director of
Curriculum Development
Surgery Residency Program
Tallahassee Memorial Healthcare
Tallahassee, Florida

Carlos Ramirez T Sanchez, MD

Associate Professor
Department of Surgery
University of Puerto Rico School of Medicine
P. R. Medical Center
Chief of Surgery
Department of Surgery
San Juan VA Med Center
San Juan, Puerto Rico

Areti Tillou, MD, MEd

Professor, Vice Chair of Education

Department of Surgery
David Geffen School of Medicine
University of California, Los Angeles
Los Angeles, California

Jacquelyn Seymour Turner, MD

Associate Professor
Department of Surgery
Morehouse School of Medicine
Grady Memorial Hospital
Atlanta, Georgia

Andrew M. Vahabzadeh-Hagh, MD

Assistant Professor
Department of Surgery
Division of Otolaryngology
UC San Diego
UC San Diego Health
La Jolla, California

Christine E. Van Cott, MD

Associate Professor
Department of Surgery
Frank H. Netter MD School of Medicine Quinnipiac University
Hamden, Connecticut
Faculty Surgeon
Department of Surgery
St. Vincent's Medical Center
Bridgeport, Connecticut

Laura Vick, MD

Associate Professor
Student Clerkship Director
Department of Surgery
University Mississippi Medical Center
Jackson, Mississippi

Rajalakshmi N. Warriar, MD

Clinical Assistant Professor
Department of Surgery

Texas A&M Health Sciences Center
Baylor Scott and White Health Care
Temple, Texas

Tyr O. Wilbanks, MD

Assistant Professor of Clinical Surgery
Department of Surgery
Albert Einstein College of Medicine
Site Director
Wakefield Division
Department of Surgery
Montefiore Medical Center
Bronx, New York

Isaac Yang, MD

Associate Professor
Neurosurgery, Radiation Oncology, and Head and
Neck Surgery
David Geffen School of Medicine at UCLA
Neurosurgeon
Neurosurgery, Radiation Oncology, and Head and
Neck Surgery
Ronald Reagan UCLA Medical Center
Los Angeles, California

Contents

Preface

Acknowledgments

Contributors

Chapter 1

Perioperative Evaluation and Management of Surgical Patients

Timothy R. Shope

Adam Kabaker

Chapter 2

Fluids, Electrolytes, and Acid–Base Balance

Rahul J. Anand

James Gregory

Joseph Iocono

Chapter 3

Surgical Nutrition

Gail A. M. Cresci

Jay M. MacGregor

Sean Patrick Harbison

Chapter 4

Surgical Bleeding: Bleeding Disorders, Hypercoagulable States, and Replacement Therapy in the Surgical Patient

Hollis W. Merrick III

Jared M. Huston

Timothy A. Pritts

Carlos Ramirez Tanchez

Mary R. Smith

Chapter 5

Surgical Shock

Charity Evans

Zachary M. Bauman

Clairice Cooper

Jeannette M. Capella

Chapter 6

Surgical Critical Care

Melissa E. Brunsvold

Brian J. Daley

Nicole A. Stassen

Chapter 7

Wounds and Wound Healing

Annesley W. Copeland

Shannon Fraser

Juliet Georgia Holder-Haynes

Brian Lewis

Chapter 8

Surgical Infection

Ho H. Phan

Tiffany Lasky

Chapter 9

Trauma

H. Scott Bjerke

Felix Lui

Areti Tillou

Frederick A. Luchette

Chapter 10

Burns

Anthony Baldea

Jong Lee

Tina Palmieri

Chapter 11

Abdominal Wall, Including Hernia

Tananchai A. Lucktong

Thomas L. Gillespie

Gaétan Brochu

Rachel L. Slotcavage

Chapter 12

Esophagus

Emily Speer

James N. Lau
James A. McCoy

Chapter 13

Stomach and Duodenum

Forrest D. Griffen
John T. Paige
Sajani Shah
Michael J. Sweeney

Chapter 14

Small Intestine and Appendix

John D. Mellinger
Demetri J. Merianos
Megan M. Rapp
Tyr O. Wilbanks

Chapter 15

Colon, Rectum, and Anus

Gregory J. Gallina
Imran Hassan
Jesse Moore
Jacquelyn Seymour Turner

Chapter 16

Biliary Tract

O. Joe Hines
Meredith J. Sorensen
Uretz J. Oliphant
Saad Shebrain

Chapter 17

Pancreas

Anthony G. Charles
Steven J. Eskin
Christopher Steffès

Chapter 18

Breast

Ted A. James
Laura Vick

Chapter 19

Surgical Endocrinology

Arundhati Ghosh

Hadley E. Ritter

Benjamin C. James

Abbey L. Fingeret

Chapter 20

Liver and Spleen

Jesse Clanton

Christine E. Van Cott

Rajalakshmi N. Warriar

Gina L. Adrales

Adnan Alseidi

Chapter 21

Transplantation

Amy R. Evenson

Enjae Jung

Chapter 22

Surgical Oncology: Malignant Diseases of the Skin and Soft Tissue

James M. Nottingham

Nancy L. Gantt

Michael Hulme

Chapter 23

Pediatric Surgery: Surgical Diseases of Children

Hayden W. Stagg

Jonathan Meisel

Andreana Butter

Dan C. Little

Chapter 24

Plastic Surgery: Diseases of the Skin and Soft Tissue, Face, and Hand

Seung Ah Lee

Gregory R. D. Evans

Gregory A. Greco

Chapter 25

Cardiothoracic Surgery: Diseases of the Heart, Great Vessels, and Thoracic Cavity

Irina Shakhnovich
Gary Randall Green
Peyman Benharash
Kwame S. Amankwah

Chapter 26

Diseases of the Vascular System

James B. Alexander
Jessica Beth O'Connell
Roman Nowygrod
Matthew R. Smeds

Chapter 27

Otolaryngology: Diseases of the Head and Neck

Gerald S. Berke
Zafar Sayed
Andrew M. Vahabzadeh-Hagh

Chapter 28

Orthopedic Surgery: Diseases of the Musculoskeletal System

John J. Murnagham
Justin Siebler

Chapter 29

Urology: Diseases of the Genitourinary System

Isaac Yi Kim
Chad A. Lagrange

Chapter 30

Neurosurgery: Diseases of the Nervous System

Isaac Yang

Index

Perioperative Evaluation and Management of Surgical Patients

Timothy R. Shope and Adam Kabaker

PREOPERATIVE EVALUATION

Surgery and anesthesia profoundly alter the normal physiologic and metabolic states. The task of the preoperative evaluation is to estimate the patient's ability to respond to these stresses in the postoperative period. Perioperative complications are often the result of failure, in the preoperative period, to identify underlying medical conditions, maximize the patient's preoperative health, or accurately assess perioperative risk. Sophisticated laboratory studies and specialized testing are no substitute for a thoughtful and careful history and physical examination. Sophisticated technology has merit primarily in confirming clinical suspicion.

This discussion is a review of the elements in the patient's history or findings on physical examination that may suggest the need to modify care in the perioperative period.

Preoperative Screening Tests and Consultations

It is standard practice in most North American hospitals for doctors to order a battery of routine preoperative screening tests on otherwise asymptomatic patients, under the mistaken belief that this practice improves patient safety and outcome by identifying unsuspected conditions that could contribute to perioperative morbidity and mortality. This indiscriminate practice is expensive and unwarranted. In fact, the potential harm caused by the routine screening of asymptomatic patients is greater than any benefit derived from uncovering occult abnormalities. The time and resources needed to chase unanticipated results, the occasional performance of additional invasive (and risky) secondary procedures, and the fact that 60% of these abnormal results are ignored, are arguments against unselected screening. Obtaining data to establish a "baseline" is not recommended for the asymptomatic patient. Normal laboratory results obtained within 4 months of an elective operative procedure need not be repeated, because abnormalities can be predicted on the basis of the patient's history. Preoperative screening tests are not a substitute for a comprehensive history and physical examination focused on identifying comorbidities that may influence perioperative management. The need for emergency surgery, especially for patients who cannot provide historical data, obviously alters these recommendations.

Routine screening of hemoglobin concentration is performed only in individuals undergoing procedures that are associated with extensive blood loss (typically >500 mL), or who may be harboring anemia unbeknownst to the treating team. Patients with a history of anemia, malignant disease, renal insufficiency, cardiac disease, diabetes mellitus, or pregnancy should have baseline determinations of serum hemoglobin concentration.

Evaluation of baseline serum electrolyte concentrations, including serum creatinine, is appropriate in individuals whose history or physical examination suggests chronic medical disease (e.g., diabetes, hypertension, cardiovascular, renal, or hepatic disease). Patients with the potential for loss of fluids and electrolytes, including those receiving long-term diuretic therapy, and those with intractable vomiting, should also have preoperative determination of serum electrolytes. The elderly are at substantial risk for chronic dehydration, and testing is appropriate in these patients as well.

Preoperative urinalysis is recommended only for patients who have urinary tract symptoms or a history of chronic urinary tract disease, or in those who are undergoing urologic procedures.

Specialty consultation may be required to optimize the patient's chance for a successful operation. Medical consultants should not be asked to "clear" patients for a surgical procedure; their primary value is in helping to define the degree of perioperative risk and making recommendations about how best to prepare the patient to successfully undergo the operation and postoperative course. Once this risk is determined, the surgical team, in conjunction with the patient or the patient's family, may discuss the advisability of a planned surgical approach to the patient's illness. Postoperative consultation should be sought when the patient has unexpected complications or does not respond to initial maneuvers commonly employed to address a specific problem. For example, a nephrology consultation is in order for a patient who remains oliguric despite appropriate intravascular volume repletion, particularly if the creatinine level is rising. Likewise, consultation should be obtained from specialists who have expertise in areas that the treating physician does not have. For example, a general surgeon would be well advised to obtain consultation from a cardiologist for a patient who had a postoperative myocardial infarction, no matter how benign the myocardial infarction appears.

Cardiac Evaluation

Alterations in physiology occurring in the perioperative period impose significant stress on the myocardium. The surgical stress response involves a catecholamine surge in response to the pain and anxiety associated with the operative procedure or the disease process itself. The result is an increase in the myocardial oxygen requirement. A second alteration suppresses the fibrinolytic system, predisposing the patient to thrombosis. Myocardial ischemia secondary to coronary artery disease can cause cardiac segments in which blood flow is further reduced by occlusive disease, putting these segments at risk during additional stress. The urgency of the required surgery may alter the risk/benefit ratio and determine how complete the preoperative cardiac evaluation will be. An electrocardiogram may be indicated for select patients with higher risk procedures and significant medical comorbidities, including known coronary artery disease, significant arrhythmia, peripheral arterial disease, or other significant structural heart disease. Further testing with an echocardiogram or cardiac stress test may also be warranted in high-risk patients with poor or unknown functional capacity. As mentioned earlier, routine screening is not useful in lower-risk patients undergoing noncardiac surgery. Higher risk patients with preserved functional capacity may also be able to forego additional testing.

Pulmonary Evaluation

The reported incidence of postoperative pulmonary complications is between 2% and 19%, depending on the definition of postoperative pulmonary complications. This incidence is comparable to that of postoperative cardiac complications and has a similar adverse impact on morbidity, mortality, and length of stay. The purpose of a preoperative pulmonary evaluation is to identify patients at risk for perioperative complications and long-term disability. In general, there is no need for routine chest radiographs or pulmonary function tests. Chest radiography is recommended for patients undergoing intrathoracic procedures and those with signs and symptoms of active pulmonary disease. Specialized testing is reserved for patients who have significant risk or who are expected to undergo an operation that carries a relatively high intrinsic risk of pulmonary complications.

Potential risk factors for postoperative pulmonary complications can be related to either the patient or the procedure. Patient-related risk factors include age, chronic lung disease, tobacco abuse, congestive heart failure, functional dependence, and the American Society of Anesthesiologist (ASA) classification. The ASA classification system stratifies patients into six categories on the basis of their overall health, from a normal, healthy patient in ASA I, to a moribund patient in ASA V, to an organ donor in ASA VI. The system was not intended to predict operative risk; however, several studies show the rate of postoperative pulmonary complications increases with higher ASA classifications.

Preoperative pulmonary assessment not only determines factors that can lead to increased risk but also identifies modifiable factors that can reduce the risk of pulmonary complications. Preoperative interventions that may reduce postoperative pulmonary complications include smoking cessation for at least 6 weeks preoperatively, inspiratory muscle training, bronchodilator therapy, antibiotic therapy for preexisting infection, and pretreatment of asthmatic patients with steroids.

THE PATIENT WITH RENAL DYSFUNCTION

Traditionally, patients with renal dysfunction were classified under the broad categories of chronic renal failure or acute renal failure (ARF). However, in order to standardize the definitions and better evaluate these patients, the use of the terms chronic kidney disease (CKD) or acute kidney injury (AKI) is recommended. CKD is defined as either kidney damage or reduced kidney function for three or more months. End-stage renal disease, a commonly used term, indicates chronic treatment by dialysis or transplantation and does not refer to a specific degree of kidney function. AKI encompasses the entire range of ARF from small changes in serum creatinine to loss of function requiring dialysis. AKI can be classified according to prerenal, renal, and postrenal causes. Perioperatively, the most common cause of AKI is secondary to acute tubular necrosis (ATN). The risk of AKI in surgical patients has been estimated to be approximately 1%. Factors associated with an increased risk of AKI include age, past history of kidney disease, left ventricular ejection fraction of <35%, cardiac index <1.7 L/min/m², hypertension, peripheral vascular disease, diabetes mellitus, emergency surgery, and type of surgery. The surgeries with the highest risk include coronary artery surgery, cardiac valve surgery, aortic aneurysm surgery, and liver transplant surgery.

It is estimated that approximately 15% of the general population in the United States has CKD. Surgery presents significant risks to patients with CKD or those with, or at risk of, AKI. The metabolic consequences

of renal dysfunction frequently require special preparation of the patient for an elective surgical procedure. Meticulous attention to perioperative care can reduce the complication rate in patients with acute or chronic renal impairment.

The normochromic, normocytic anemia often seen in patients with CKD is usually well tolerated. The added stress and oxygen requirements that follow a surgical procedure, however, may have adverse consequences. Immune responses are deficient, and, as a result, the potential for infectious complications may be increased. Many patients with CKD are carriers of blood-borne pathogens and also develop antibodies because of multiple transfusions, which can significantly delay typing and screening of blood products. Chronic coagulopathy secondary to heparinization during dialysis, or the coagulopathy associated with uremia, may exaggerate blood loss during surgery or in the perioperative period. A coagulation profile may help identify intrinsic deficiencies. D-Desamino arginine vasopressin (DDAVP) promotes the release of von Willebrand's multimers from endothelial cells. Thus, a dose of DDAVP may be of use preoperatively in addressing the thrombocytopathy of CKD.

Daily weighing and accurate intake and output records are essential. Maintenance of euvolemia and renal perfusion is the goal in the perioperative management of patients with CKD or AKI. Avoidance of hypotension and careful administration of medications can prevent exacerbation of renal failure. Most drugs can be nephrotoxic, and doses must be adjusted frequently on the basis of an estimated degree of renal function. Analgesic requirements in the perioperative period are an important consideration in patients with AKI or CKD, as opioids can accumulate in patients with CKD, placing them at a higher risk of respiratory depression. Nonsteroidal anti-inflammatory drugs are generally not recommended because of their nephrotoxic side effects.

Despite the formidable spectrum of potential problems faced by the surgical patient who has CKD, elective surgery can be performed safely in this patient group. Precise fluid management in these patients may be assisted with the judicious use of invasive monitoring (e.g., central venous pressure monitoring or esophageal Doppler monitoring) as the situation dictates. Electrolytes, particularly potassium, calcium, magnesium, and phosphorous, must be followed carefully. The assistance of a clinical pharmacist is indispensable to providing advice on how to adjust the dosage and scheduled administration of medications to these patients. Renal function is monitored by accurate assessment of the fluid balance and periodic measurements of the markers of renal function (creatinine and blood urea nitrogen). Renal dialysis may be needed when the patient cannot manage his or her own fluid balance, or when the detoxification or excretory function of the kidney is not performing properly. Examples of this would include volume overload with overt congestive heart failure in an anuric patient, life-threatening hyperkalemia, and intractable acidosis.

THE PATIENT WITH HEPATIC DYSFUNCTION

Hepatic dysfunction was traditionally seen among patients with alcoholic hepatitis or chronic viral hepatitis. Although the incidence of these conditions has not changed, the overall number of patients with hepatic dysfunction has significantly increased with the obesity epidemic. Nonalcoholic fatty liver disease has become the most common cause of chronic liver disease in the United States. Routine testing with liver biochemical tests preoperatively for screening purposes in asymptomatic patients without risk factors or physical findings

indicating liver disease is not recommended. When liver disease is suspected on the basis of physical examination findings or liver biochemical abnormalities, additional investigations should be undertaken, and should include biochemical and serologic testing for viral hepatitis, autoimmune liver disease, and metabolic disorders and radiologic evaluation with abdominal ultrasonography, magnetic resonance imaging, or computed tomography scans. Although serologic and radiologic testing is often adequate for diagnosis and perioperative risk assessment, liver biopsy remains the gold standard for the diagnosis and staging of liver disease.

The mortality of patients with liver disease depends on the degree of hepatic dysfunction, the nature of the surgical procedure, and the presence of comorbid conditions. There are several contraindications to elective surgery in patients with liver disease, as shown in Table 1-1. When these contraindications are absent, patients with liver disease should undergo a thorough preoperative evaluation and their liver dysfunction should be optimized prior to elective surgery. Because of their increased perioperative risk for mortality, patients with advanced liver disease should be managed by nonoperative measures.

TABLE 1-1 Contraindication to Elective Surgery in Patients with Liver Disease

Acute liver failure
Acute kidney injury
Acute viral hepatitis
Alcoholic hepatitis
Cardiomyopathy
Hypoxemia
Severe coagulopathy (despite treatment)

In patients with cirrhosis, the Child-Pugh classification and Model for End-stage Liver Disease (MELD) score should be calculated to assist in preoperative risk assessment. The Child-Pugh class is based on the serum bilirubin and albumin levels, prothrombin time, and severity of encephalopathy and ascites (Table 1-2). In addition to predicting mortality, the Child-Pugh classification correlates with the frequency of postoperative complications, which include liver failure, worsening of encephalopathy, bleeding, infection, renal failure, hypoxia, and ascites. In general, elective surgery is well tolerated in patients with Child class A cirrhosis, is permissible with preoperative preparation in patients with Child class B cirrhosis (except those undergoing extensive liver resections or cardiac surgery), and is contraindicated in patients with Child class C cirrhosis.

TABLE 1-2 Child-Pugh Classification of Cirrhosis

Class	Albumin	Bilirubin	Ascites	Encephalopathy	Nutritional State	Mortality Rate (%)
A	>3.5	<2.0	Absent	Absent	Good	<10
B	3.0–3.5	2.0–3.0	Minimal	Minimal	Fair	40

C	<3.0	>3.0	Severe	Severe	Poor	>80
---	------	------	--------	--------	------	-----

The MELD score is based on serum bilirubin, serum creatinine, and the international normalized ratio. Scores range from 6 to 40, with 6 reflecting “early” disease and 40 “severe” disease. In patients undergoing laparoscopic cholecystectomy with a MELD score of <8, the mortality is 0%, whereas if the MELD score is >8, then the mortality is around 6%. Among patients undergoing abdominal surgery (other than laparoscopic cholecystectomy), orthopedic surgery, and cardiovascular surgery, patients with a MELD score of 7 or less have a mortality rate of 5%, patients with a MELD score of 8 to 11 have a mortality of 10%, and patients with a MELD score of 12 to 15 have a mortality of 25%.

The patients with advanced liver disease are at an increased risk of developing ascites. Ascites increases the risk of wound dehiscence and abdominal wall hernias after abdominal surgery. Also, large-volume ascites can impair ventilation and cause respiratory compromise. Ascites can be drained at the time of surgery; however, it typically reaccumulates within days. Preoperative control of ascites with diuretics or transjugular intrahepatic portal caval shunt (TIPS) is recommended. Medical therapy for ascites includes salt restriction to 2 g/day with the combination of spironolactone and furosemide.

The underlying etiology of liver dysfunction in a significant majority of patients is alcohol; therefore, in the perioperative period, these patients are at risk for alcohol withdrawal. The alcoholic patient is protected from withdrawal symptoms by the administration of proper sedatives. The onset of mild withdrawal symptoms can occur anywhere from 1 to 5 days after alcohol is discontinued. Major symptoms generally peak at approximately 3 days, but have occurred as long as 10 days after withdrawal. These include delusions, tremors, agitation, and tachycardia. Benzodiazepines may prevent major withdrawal symptoms if they are instituted prophylactically. Untreated delirium tremens carries a postoperative mortality rate of as high as 50%. This rate is reduced to 10% with proper treatment.

Patients with liver disease are at risk for increased bleeding. This impaired hemostasis can be due to decreased production of clotting factors because of hepatic synthetic dysfunction, or depletion of vitamin K stores due to malnutrition or decreased intestinal absorption. Platelet abnormalities, both in number and function that can lead to bleeding tendencies, are found in patients with advanced liver disease because of portal hypertension-induced splenic sequestration and alcohol-induced bone marrow suppression.

Patients with liver disease are at significant risk for protein-energy malnutrition, and patients with cholestatic liver disease are at risk for fat-soluble vitamin malabsorption. Patients with alcohol-induced liver disease are often deficient in thiamine and folate and have depleted levels of total body potassium and magnesium. These elements should be aggressively replaced to prevent abnormalities of glucose metabolism and cardiac arrhythmia. Wernicke-Korsakoff syndrome (i.e., ataxia, ophthalmoplegia, and confusion) may follow if thiamine is not administered prior to the administration of glucose.

For a more complete discussion of surgical diseases of the liver, see Chapter 20, Liver and Spleen.

THE DIABETIC PATIENT

Glycemic control is maintained by a balance between insulin and counterregulatory hormones such as glucagon, epinephrine, cortisol, and growth hormone. Surgical stress induces a neuroendocrine response with

release of these counterregulatory hormones, which results in peripheral insulin resistance, increased hepatic glucose production, and impaired insulin production with the potential for hyperglycemia and even ketoacidosis in some cases. The extent of this response depends on the complexity of the surgery and the nature of postoperative complications. The task of the surgeon in managing the diabetic patient is to achieve euglycemia. It is well understood that if blood glucose levels are too low, death can quickly ensue because of starvation of glucose-dependent tissues (particularly, the brain) of their obligatory substrates. Traditionally, surgeons have erred on the side of hyperglycemia, reasoning that modest hyperglycemia is better tolerated than hypoglycemia. Recent data would suggest that it is possible, at least in the critical care environment, to achieve euglycemia safely and with better outcomes using a continuous infusion of insulin. However, the safe application of this practice to the noncritical care environment has yet to be demonstrated.

The preoperative evaluation of a diabetic patient includes assessment of metabolic control and any diabetes-associated complications including cardiovascular disease, autonomic neuropathy, and nephropathy, which could impact surgical outcomes.

Gastroparesis, which is believed to be caused by autonomic neuropathy, may delay gastric emptying and increase the likelihood of aspiration. Gastroparesis is suggested if the patient has a history of prolonged fullness after eating or of constipation. A splash of fluid heard with the stethoscope over the stomach at a time when the stomach should be empty may suggest the presence of gastroparesis.

The risk of infection is substantially greater for the patient with diabetes. Hyperglycemia has an adverse effect on immune function, especially phagocytic activity. The reduced blood flow in patients with vascular disease, especially to the extremities, retards wound healing. Because most peripheral vascular disease in the patient with diabetes is small vessel in nature, palpable pulses are common, even in the face of tissue ischemia. Often, the extent of small vessel disease extends deep into the tissue, sparing the skin, much like a cone whose base is directed peripherally and whose apex extends in the central portion of the extremity proximally. For a patient with diabetes, ingrown toenails or minor injuries to the feet are potentially serious problems that can lead to amputation or mortality. Therefore, even minor procedures on the extremities of diabetic patients are approached with utmost caution.

Patients who require insulin to control their diabetes must have their dose adjusted to compensate for periods when food is not allowed or when the hyperglycemic response to the stress of illness, surgery, or trauma is clinically significant. Patients who have diabetes that was previously controlled by diet or oral agents may require insulin in the perioperative period. Infectious etiologies of surgical disease or postoperative infections may promote hyperglycemia and even ketoacidosis. On the contrary, overzealous administration of insulin may lead to hypoglycemia.

The perioperative management of patients with diabetes is approached as follows:

1. Insulin is available in several types and is typically classified by its length of action. Rapid-acting and short-acting insulin preparations are usually withheld when the patient stops oral intake, usually at midnight the day before surgery. Intermediate-acting and long-acting insulin preparations are administered at two-thirds the normal evening dose the night before surgery and half the normal morning dose the morning of surgery. Long-acting oral agents are stopped 48 to 72 hours before surgery, whereas short-acting agents can be withheld the night before or the day of surgery.

2. The ideal method of providing insulin in the perioperative period is debatable. Any regimen should, however, (1) maintain adequate glycemic control to avoid hyperglycemia or hypoglycemia, (2) prevent metabolic disturbances, and (3) be easy to understand and administer. The patient should receive a continuous infusion of 5% dextrose to provide 10 g glucose/hour. Fingerstick glucose levels are monitored intraoperatively and followed postoperatively at least every 6 hours. The goal is to maintain a glucose level of between 120 and 180 mg/dL. It is generally considered preferable to have the patient at the higher end of this range because of the adverse consequences of hypoglycemia. Sliding scale use of subcutaneous insulin has been the standard method of glucose control in surgical patients. Alternatively, intravenous insulin can be used with a continuous infusion of 1 to 3 units/hour of intravenous insulin being given. This approach is particularly helpful in the brittle diabetic. In the postoperative period, close attention should be paid not only to the patient's blood sugar but also to the patient's carbohydrate intake.
3. Diabetic ketoacidosis (DKA) can develop in patients with either type I or type II diabetes. DKA is deceptively easy to overlook because it can mimic postoperative ileus. It may present as nausea, vomiting, and abdominal distension, or in association with polyuria (which is commonly mistaken for mobilization of intraoperative fluids). A glucose level that is <250 mg/dL does not mean that the patient is not at risk for DKA; DKA develops because of the metabolism of fuel in the absence of glucose. Hence, the development of DKA does not depend on a certain level of glucose, but on the absence of insulin.

THE ADRENALLY INSUFFICIENT PATIENT

Historically, any patient who had received even small doses of glucocorticoid within the 12-month period before surgery was given preoperative glucocorticoid coverage, often in amounts well exceeding those produced by the hypothalamic–pituitary–adrenal (HPA) axis even in times of stress. To keep the issue of glucocorticoid replacement in some sort of perspective, it is useful to remember that patients with Cushing's syndrome produce the equivalent of 36-mg hydrocortisone/day.

Additionally, appreciation of the adverse effects of glucocorticoids has prompted a reconsideration of preoperative glucocorticoid coverage. Documented complications of glucocorticoid therapy include increased susceptibility to infection, impaired tissue healing, and abnormalities of glucose metabolism. Although high-dose glucocorticoid use was previously thought to be linked to upper gastrointestinal hemorrhage, more recent data have called this association into question.

So then, who should be considered for glucocorticoid supplementation, and how much should be given? A prednisone-equivalent dose of 20 mg/day for at least 3 weeks can be presumed to be associated with HPA axis suppression. Physical findings of a Cushingoid appearance should also raise the index of suspicion.

Present recommendations are based on the degree of surgical stress anticipated (i.e., minor, moderate, or major) and are detailed in Table 1-3. In all cases, patients should receive their morning steroid dose with a sip of water.

TABLE 1-3 Stress Steroid Coverage

Magnitude of Procedure	Steroid Replacement: Take Usual Morning Steroid Dose, and:
Minor procedures or surgery under local anesthesia (e.g., inguinal hernia repair)	No extra supplementation is necessary.
Moderate surgical stress (e.g., lower extremity revascularization, total joint replacement)	50 mg hydrocortisone IV just before the procedure and 25 mg of hydrocortisone every 8 hr for 24 hr. Resume usual dose thereafter.
Major surgical stress (e.g., esophagogastrectomy, total proctocolectomy)	100 mg of hydrocortisone IV just prior to induction of anesthesia, and 50 mg every 8 hr for 24 hr. Taper dose by half per day to maintenance level.

IV, intravenous.

THE PREGNANT PATIENT

Multiple anatomic and physiologic changes accompany a normal pregnancy, altering the presentation of many surgical diseases and mimicking others. The pregnant woman's response to these conditions can also be altered. The enlarging uterus displaces abdominal viscera and can alter the location of pain in some common intra-abdominal conditions such as appendicitis. A gravid uterus can compress the inferior vena cava and reduce venous return when the woman assumes the supine position. Pelvic venous compression produces or exacerbates hemorrhoids in over one-third of pregnant women. Lower extremity venous insufficiency and the hypercoagulable state of pregnancy itself increase the risk of venous thromboembolic events, especially if the pregnant patient is placed at bed rest.

The surgeon caring for a pregnant woman is caring, in effect, for two patients, and the mother's physiology is often preserved at the expense of reduced uterine perfusion. Some of the most significant physiologic changes during pregnancy occur to the circulatory system. Heart rate, stroke volume, and plasma volume are increased. Erythrocyte volume is also increased but not to the same degree as plasma volume, resulting in a reduction of the hematocrit. This increase in blood volume can mask blood loss or delay the classic presentation of hypovolemia, especially after injury. The appearance of normal vital signs can be deceptive and obscure fetal distress. The leukocytosis associated with a normal pregnancy reduces the utility of this laboratory test.

Respiratory rate and tidal volume are increased. This increase in minute ventilation lowers the arterial partial pressure of carbon dioxide. This occurs despite a reduction in functional residual capacity and residual volume imposed by the restriction of diaphragmatic motion secondary to the enlarging uterus. Postoperatively, the potential for atelectasis and other pulmonary complications is increased.

Most pregnant women experience reflux symptoms to some degree. Gastric acid production is increased slightly, but the primary problem is the delay in gastric emptying, the result of the action of progesterone in reducing gastric smooth muscle contractility. Nausea and vomiting are common in the first trimester, and these symptoms can be confused with gastrointestinal conditions that are surgical in nature.

It is best when possible to avoid a surgical procedure during pregnancy, but surgical emergencies must be handled when they present. If surgery is necessary, it is best performed during the second trimester, when the risk of precipitating spontaneous abortion or early labor is lowest. Precipitating labor, and perhaps fetal demise, appears to be related more to the underlying pathology than the anesthesia. Laparoscopy can be performed safely during the second trimester, albeit with changes in trocar positioning and reducing

abdominal insufflation pressure.

One in every fourteen pregnancies is complicated by injury. Every injured woman of childbearing age should be screened for pregnancy. As noted earlier, the changes in a woman's physiology may mask severe fetal distress. Resuscitation of the fetus requires dutiful attention to preserving the mother's blood volume and oxygenation. The classic manifestations of hemorrhagic shock signify that the fetus has been in distress for some time. Early fetal monitoring is essential in the initial assessment and resuscitation of the pregnant trauma patient. Diagnostic studies should be obtained when needed and not withheld for fear of teratogenesis. Indications for surgical exploration following maternal trauma include intraperitoneal hemorrhage, hollow visceral injury, penetrating abdominal injury, and uterine or fetal injury.

Fetal loss occurs in 15% of all women severely injured during pregnancy. Placental abruption can occur even after minor injury and is not consistently accompanied by vaginal bleeding. The presence of a hard uterus, larger than expected for gestational age, is suspicious for abruption. Disseminated intravascular coagulopathy is an ominous complication that can occur with hours of placenta abruption or amniotic fluid embolization. Because sensitization of Rh-negative women occurs with miniscule amounts of fetal Rh-positive blood, all injured Rh-negative women should be considered for Rh-immunoglobulin therapy, unless the injury is relatively minor and remote from the uterus.

THE GERIATRIC PATIENT

The aging of the American population will continue for many decades to present some special challenges to surgeons. The elderly have less reserve than their younger counterparts. They are often on medications that can distort physiologic responses (e.g., β -blockers). They are also often on medications that can impact the response to surgery (e.g., warfarin or platelet aggregation-inhibiting agents). Their ability to negotiate everyday activities may be impaired at baseline, perhaps because of sensory impairment, difficulty in ambulation, or dementia. One of the conundrums that arises in the context of providing surgical care for an elderly patient is whether to proceed with an aggressive plan of intervention. It is always important that the patient and physician talk openly about the level of aggressiveness to be exerted on behalf of the patient. In the elderly, this issue assumes critical proportions. Repeated discussions with patients and their families should be held, beginning preoperatively and continuing in the postoperative phase. Generally, patients wish to feel that aggressive medical care will be rendered as long as there is a reasonable chance for meaningful survival. Although these discussions are uncomfortable, they are as important to the patient's care as any component of the historical database. It is also important to remember that surgical care is rendered among individuals who take a personal interest in the overall well-being of the patient. Sometimes, this means that medical care focuses more on alleviating pain than on prolonging life. These discussions are best held in a quiet, comfortable place, away from distractions. It is also important to note that discussions about end-of-life issues do not constitute some sort of legal activity. There are no forms to be signed. These discussions are just like any other conversation a doctor and patient might have about the patient's care, in which the strengths and weaknesses of different approaches are compared, until the physician and patient arrive at a plan of action. The special difference, of course, is that end-of-life discussions are the patient's best chance to determine his or her destiny. These discussions should be treated with the reverence that such subject matter would naturally

evoke.

OPERATIVE MANAGEMENT

Informed Consent

The relationship between a patient and his or her surgeon is one of the strongest in any professional endeavor. The patient comes to the surgeon with a problem, the solution to which may include alteration of the patient's anatomy while he or she is in a state of total helplessness. There is an immense duty on the part of the surgeon to merit this level of trust. Part of earning this trust involves honest discussions with patients and their families about available choices (including the choice not to operate) and their consequences.

Once the surgeon has gathered information sufficient to identify the likely problem and its contributory factors, the surgeon then identifies a number of reasonable courses of action to pursue the evaluation or treatment of the patient's problem. These strategies are discussed in layman's terms with the patient (and family where appropriate). Together, the patient and the surgeon select the course of action that seems best. This is what is meant by informed consent. Informed consent is a process, not an event, and not a form. It is the process wherein the patient and surgeon together decide on a plan. *Informed consent* is different from a *consent form*. A consent form is intended to serve as legal documentation of these discussions between the physician and the patient. It is an unfortunate reality that consent forms must serve as a shield behind which care providers may take shelter should a tort claim be filed against them. Informed consent often takes place not just in one session, but over time, in multiple sessions, as the patient has time to digest the information and formulate further questions.

Sometimes, patients cannot speak for themselves. In these situations, the health care team will turn to those who might reasonably be thought to be able to speak on behalf of the patient. Usually, but not always, this is the next of kin. (The reader is strongly encouraged to become familiar with pertinent state law on this matter.) These individuals are known as surrogate decision makers. Another concept that arises in this context is advance directives. *Advance directives* are legal documents that inform care providers about the general wishes of the patient regarding the level of care to be delivered should the patient not be able to speak for himself or herself. Most people wish to receive enough medical care to alleviate their suffering and to give them a reasonable chance of being able to enjoy the remainder of their life in a functional manner. The definitions of "reasonable" and "functional" will vary among individuals, but these are the causes that advance directive documents are intended to serve.

Finally, there will be times when there is nobody present who can speak for the patient in a time frame that permits acceptable medical care. In these circumstances, the physician must remember that the first duty is to the patient, and that duty is to improve the patient's life. Improving life is not always the same thing as prolonging life. It is the duty of the physician to manage this aspect of the patient's care in a reverential and respectful manner. There will be times when physicians must make difficult judgments about matters of life and death. The responsible physician does so expeditiously and thoughtfully, without attempting to evade the painful dilemmas that arise.

The student is referred to any number of excellent sources for further information on the subject of medical ethics. One example is *The Hastings Center Report*, a journal devoted to ethical issues.

Documentation

The medical record is a concise, explicit document that chronologically outlines the patient's course of treatment. There are three primary purposes of the medical record. The first purpose is to record in one common and accessible location the data and thought processes that form the basis for the treatment team's understanding of the patient's status and the rationale for the treatment plans proposed for the patient. This section of the chart contains progress notes from various disciplines (physicians; nurses; respiratory therapists; occupational, speech, and physical therapists; clinical pharmacists; clergy; nutrition support services; and so forth). It also contains data from laboratory and other diagnostic studies. The second purpose of the chart is to transmit instructions about the patient's care. This is the "orders" section. The final purpose of the chart is to provide a record of the events that occurred during the patient's care.

The medical record can be the physician's and the patient's best ally or worst enemy. Documentation of all findings, results, rationales for diagnostic and management strategies, and explanations to the patient, particularly in terms of risks, benefits, anticipated results, and therapeutic alternatives, can protect both the patient and the physician. The art in mastering the medical record is achieving a balance between brevity and completeness.

Notes

Careful thought should be given to the information placed in the record; this information must be accurate and relevant to the course of treatment or diagnostic workup. The electronic medical record allows easy copying and pasting of information. This practice should be used with great caution as misinformation can be propagated throughout the medical record. Immediately after the surgery, it is essential to record a brief operative note including the important elements of the operation, with consideration given to recording information that might be important in the immediate perioperative period, such as complications, blood loss, fluid replacement, and urine output.

A note the night of the surgery or a postoperative check should be recorded to document the condition of the patient after the operation. Important information to be included in this note would be the patient's comfort level and vital signs, fluid balance, pertinent examination findings, and any critical laboratory values caregivers would need to know within the next few hours.

Daily progress notes record the patient's clinical course throughout his or her hospital stay. Noting the hospital day number, the postoperative day, or the days after injury is helpful. The format for progress notes varies among hospitals and even among services within the hospital.

Event notes should be recorded whenever there is an unexpected event in the patient's course. These should briefly summarize what the problem was and the reasons for the steps taken to address the problem. Discharge notes should be concise and list the patient's reason for hospitalization (also referred to as the "principal diagnosis"), a brief summary of the patient's hospital course, what medications the patient is to be discharged on, what medications the patient will take after discharge, where the patient is to go after discharge, what the patient's level of activity is, and what the plan for follow-up is. It is not necessary that the discharge summary recapitulate each detail of the patient's hospitalization.

Physician's Orders

The physician's order section of the medical record should be treated with care. Orders must be entered precisely, with the intent of being followed, not interpreted. Orders should be written with sufficient detail to eliminate possible misunderstanding. Every aspect of the patient's life, including diet, level of activity, and access to the bathroom is the responsibility of the physician once the patient enters the hospital.

Orders include the elements listed in Table 1-4. Content and format may vary among institutions, but the principles are the same.

TABLE 1-4 General Considerations for Writing Orders
Physician/team responsible
Diagnosis/condition
Immediate plans
Vital signs/special checks/notification parameters
Diet
Level of activity
Special nursing care instructions
Positioning
Wound care
Tubes/drains: management and care
Intake/output: frequency
Intravenous fluids
Medications: drug, dose, route, frequency
Routine
Special
Laboratory orders
Special procedures/x-ray
Miscellaneous

Some nursing care functions must also be identified. These include special positioning, turning, pulmonary exercises, and care of wounds or drainage tubes. Patient positioning is extremely important in preventing pulmonary problems and preventing aspiration of the gastric contents in patients who are receiving enteral tube feedings. Other nursing instructions include the recording of fluid intake or output from urinary catheters and drains; specific instructions for tube care, stripping, or irrigation; and notification of the physician in the event of a specific occurrence (e.g., urine output <30 mL/hour, chest tube drainage >100 mL/hour).

To prevent potentially fatal medication errors, meticulous attention to detail is mandatory when writing medication orders. Reviewing the medication lists daily is an excellent habit.

Laboratory studies and special diagnostic procedures should be specified as well. Special procedures, such

as radiographs, require additional thought. Orders for these studies should specifically state the presumptive diagnosis and the reason for the test. Personal consultation with the radiologist or technician avoids confusion and prevents delays or unnecessary repetition of procedures. If those who perform the tests are aware of the reason for the testing, the results are nearly always more productive. Some procedures require special preparation of the patient; therefore, these instructions must be included in the orders. “Routine” or “daily” laboratory or radiology orders are wasteful, rarely contribute to care, and should be avoided. In the occasional situation in which serial studies are needed to follow some aspect of the patient’s course, a stop time should be specified (e.g., “Please draw hematocrit q6h × 24 hour”). Laboratory and diagnostic studies should be used to confirm clinical suspicions and not as a shotgun approach to reveal a diagnosis.

The miscellaneous category in Table 1-4 is intended for other orders that may be necessary, including requests for consultation, procurement of procedural permits or old records, or admission of a patient to a special study or protocol.

The orders are only as complete as you make them. Clarity allows for efficient and appropriate delivery of services.

Tubes and Drains

Gastrointestinal Tract Tubes

Nasogastric tubes are usually used to evacuate the gastric contents. They are most commonly used in patients who have ileus or obstruction. The modern nasogastric tube is a sump-type tube. The sump function is achieved by bonding a smaller diameter tube onto the larger bore tube. When the main tube is placed to continuous suction, there is a small amount of air that will be drawn in by the sump tube, preventing the development of a suction lock between the main tube and the gastric wall. Therefore, sump tubes should be placed to continuous suction.

Nasoenteric tubes are usually intended for feeding. These should be soft and fine bore. A word about safety is in order. Nothing should be instilled into a feeding tube of any kind (nasogastric or nasoenteric) unless the position of the tube is known. Auscultation of injected air over the epigastrium can be misleading; a tube can be intrabronchial and still transmit the sound of injected air to the epigastrium. The position of a feeding tube can be definitively confirmed only with a radiograph or by direct palpation at the time of operation. Instilling tube feeds, medications, or radiographic contrast material into an intrapulmonary (or intrapleural) tube can have lethal consequences.

Gastrostomy tubes may be placed surgically. When placed endoscopically, they are referred to as percutaneous endoscopic gastrostomy (PEG) tubes. They may be used for drainage or for feeding.

Jejunostomy tubes can be placed surgically or endoscopically (via the stomach). When placed endoscopically, they may be placed in combination with a PEG tube. These are typically placed for long-term nutritional access.

Respiratory Tract Tubes

Chest tubes are placed into the pleural cavity to evacuate air (pneumothorax), blood (hemothorax), or fluid (effusion). They are connected to a special suction system that (1) permits a constant level of suction (usually 20 cm H₂O), (2) allows drainage of air and liquid from the pleural cavity, and (3) prevents air from entering

the pleural space from the outside. This latter function is known as a “water seal”.

Endotracheal tubes for adults are cuffed to maintain a seal between the tracheal wall and the tube. These tubes are used when patients need short-term mechanical ventilation or when they cannot maintain a patent airway.

Tracheotomy tubes are placed directly into the trachea via the neck. They are used for patients who require long-term mechanical ventilation or who cannot maintain a patent airway over the long term.

Urinary Tract Tubes

Bladder catheters, commonly referred to as “Foley” catheters, are placed to straight drain.

Nephrostomy tubes are usually placed in the renal pelvis to drain urine above an area of obstruction or above a delicate ureteral anastomosis.

Surgical Drains

Closed suction drains (Jackson-Pratt and Hemovac are two common types) are placed intraoperatively to evacuate actual or potential fluid collections. They are usually connected to a collapsible bulb or compressible box collection receptacle.

Sump suction drains, sometimes known as Davol drains, are very large. Although they are made of silicone, they tend to be stiff. They are placed to continuous suction and are used for situations when the drainage is expected to be thick or particulate.

Passive tubes (Penrose drains) simply maintain a pathway for fluid to follow, without suction to enhance flow. These are soft, cylindrical latex drains. Because suction is not applied to them, they are very much a two-way path for bacteria.

Tubes placed percutaneously to drain abscesses are often known as “pigtail catheters” and are another example of a passive tube. They are usually placed by interventional radiologists with the help of imaging technology.

Wound Care

In general, surgical wounds heal either by primary intention or by secondary intention (see Chapter 7, Wounds and Wound Healing). To heal by primary intention means that the wound edges have been apposed, whether by sutures, staples, tapes, or dermal adhesives. To heal by secondary intention means that the wound edges have been left unapposed. Usually, there is a dressing of some sort used to collect wound fluids and help keep the wound from closing prematurely. A common situation in which healing by secondary intention would be encouraged would be in the management of an abscess. A saline-moistened cotton gauze dressing is used to gently fill the cavity. (The wound cavity should not be packed tightly because this leads to tissue ischemia.) This helps collect drainage and prevent the abscess cavity from sealing over. A variety of substances are used to moisten the gauze for wounds managed in this way. Some examples include 0.25% acetic acid solution, Dakin’s solution (sodium hypochlorite), and povidone–iodine solutions. Each of these can be shown to inhibit fibroblast proliferation in tissue culture, and neither has any special advantage over plain, sterile saline solution.

Pain Management

It is appropriate to consider the subject of pain management in surgical patients. Physicians are often justifiably criticized for neglecting to attend to the pain of their patients as closely as they might monitor, for example, their laboratory values. Asking the patient how their pain level is should be a routine part of the review of systems taken on daily rounds, in the clinic, or in the office. For patients who cannot report pain (e.g., those in the intensive care unit, who may be mechanically ventilated and unable to speak), attention to their facial expressions and vital signs will give clues as to their level of discomfort. The nature of the patient's disease process and his or her comorbidities will determine the type of pain management strategy he or she requires. For example, many patients with thoracic or abdominal incisions are well served with epidural analgesia administered by the Anesthesia Pain Service. Where possible, intravenous patient-controlled analgesia should be used for the intense pain that accompanies the early postoperative state. Once the patient is able to take medications orally, the transition to oral pain medication is simple. In the intensive care unit, where patients may not be able to manage the patient-controlled analgesia apparatus, continuous intravenous infusions of narcotics are appropriate and should be titrated by the nurse to keep the patient comfortable without being overly sedated.

Deep Vein Thrombosis Prophylaxis

Venous thromboembolism (VTE) will afflict 25% of postoperative patients if they are afforded no prophylaxis. Some surgical patients are at particular risk for VTE because they have each of Virchow's three risk factors for venous thrombosis: stasis, hypercoagulability, and endothelial injury. Patients who are immobile, who have congestive heart failure or malignancy, who undergo pelvic or joint replacement operations, or who have vertebral, pelvic, or long bone fractures are at highest risk. A variety of means have been examined in the effort to reduce the incidence of postoperative deep vein thrombosis. The American College of Chest Physicians has published extensive guidelines for optimal thromboprophylaxis while considering the risks of VTE and potential bleeding complications allowing for individualized patient care plans.

POSTOPERATIVE COMPLICATIONS

Atelectasis

Despite the frequent occurrence of atelectasis—in up to 90% of patients having a general anesthetic—there is no consensus regarding its etiology, its treatment, or even its clinical significance. The definition of atelectasis varies from that of a simple collapse of the adult alveolus to one that requires clinical features of collapse or consolidation, unexplained fever (temperature $>38^{\circ}\text{C}$), a positive chest radiograph, or evidence of infection on sputum microbiology. Alveolar unit collapse occurs with essentially all general anesthetics, regardless of the agents used.

Under anesthesia, patients do not sigh or cough, and mucociliary cleaning of the tracheobronchial tree is impaired. Mucous plugging of small airways may result. Absorption atelectasis, the uptake of gas from the alveoli in the face of proximal obstruction, further contributes to lung unit collapse. A loss or a change in the physical properties of surfactant may further contribute to the process. The effect is an increase in shunt fraction, that is, low ventilation to perfusion ratio, resulting in hypoxia. The postoperative period is

characterized by incisional pain, somnolence from analgesic use, suppressed cough, lack of mobility, and nasopharyngeal instrumentation. These factors all contribute to perpetuate a situation in which tidal ventilation is reduced and periodic re-expansion of collapsed alveolar units by maximum inspiratory efforts is suppressed.

Management of postoperative atelectasis should begin preoperatively, under ideal conditions, by encouraging cessation of smoking for 8 weeks preoperatively and instituting inspiratory exercises. Chest physiotherapy may also begin, particularly for patients with productive cough or chronic bronchitis. Re-expansion techniques (incentive spirometry) are appropriate for all patients. The most important strategies involve adequate postoperative pain management, frequently obtained with epidural analgesia, and early mobilization. One of the advantages of minimally invasive surgery is the significant reduction in atelectasis as well as other more serious pulmonary problems.

Surgical Wound Failure

Wound healing is a complex, but predictable and highly orchestrated, series of cellular, hormonal, and molecular actions that are initiated at the time of injury. The details of wound healing are discussed in Chapter 7, Wounds and Wound Healing. Acute wound healing failure involves an alteration in this process as a result of mechanical forces, infections, or aberrations of the normal biologic response of injured tissue.

Dehiscence, or acute surgical wound failure resulting in disruption of the fascial closure, is acute mechanical failure of the surgical closure. The force exerted across the wound is greater than the strength of suture material or of the fascia itself. This latter failure is generally caused by ischemia of the tissue from suture material placed too tightly or becoming too tight as edema develops at the site of wounding. Poor suturing technique can also be a reason for this failure. Local infection can also lead to destruction of the fascia.

The spontaneous discharge of serous fluid from a wound is a sign heralding acute fascial dehiscence. These patients should be returned expeditiously to the operating room for examination and repair of the closure. Occasionally, a deep space infection—a subphrenic, pelvic, or interloop abscess—is associated with this problem. (See Chapter 8, Surgical Infections, for further discussion of intra-abdominal infections.)

Surgical-Site Infection

It is estimated that over 500,000 cases of surgical-site infections occur in the more than 27 million operative procedures performed yearly, representing one-quarter of all nosocomial infections. The frequency varies from hospital to hospital, surgeon to surgeon, operation to operation, and patient to patient, and is presently followed as one of a number of quality measures reported to the federal government, tracked by third-party payers and employer consortiums and available in the public domain. Surgical-site infections are the second most common nosocomial infection and will occur in 2% to 5% of all surgical patients. Emerging antibiotic-resistant organisms are a growing problem. Surgical-site infections increase the length of hospital stay and hospital costs. Furthermore, acute wound failure can have devastating consequences in the form of fascial dehiscence, pseudoaneurysm formation, anastomotic leak, fistula formation, incisional hernia, deep space infection, and mortality.

Factors contributing to surgical-site infections are discussed in Chapter 8, Surgical Infections. Signs of

surgical-site infections are those associated with inflammation: redness (rubor), swelling (tumor), localized heat and erythema (calor), and increased pain at the incision site (dolor). Tachycardia may be the first sign and fever may develop only later. Spontaneous drainage from the surgical wound indicates that there has been a delay in recognition of this postoperative problem. Delay in recognition leads to destruction of the fascia and contributes to dehiscence or incisional hernias. Prompt drainage minimizes these sequelae and antibiotics play a secondary role, unless there are extenuating circumstances. Failure of the patient's tachycardia, fever, or ileus to resolve should suggest a deeper site of infection, and additional diagnostic studies may be necessary. Occasionally, the diagnosis is made by surgical exploration.

Guidelines have been developed by the Centers for Disease Control to minimize the incidence of surgical-site infections.

Fever

An elevation in a patient's core temperature postoperatively is so common that many mistakenly consider it a normal postoperative state. Next to requests for laxatives, analgesics, and sleep aids, calls from the nursing staff regarding temperature elevation are perhaps the most common.

The Society of Critical Care Medicine has adopted the guideline that a temperature elevation to 38.3°C is the trigger to initiate an investigation. The evaluation process begins with a review of the circumstances surrounding the patient: patient location (intensive care unit vs. ward), length of hospitalization, presence of mechanical ventilation and its duration, instrumentation (e.g., catheters, vascular lines, tubes in the nose or chest), duration of the instrumentation, medications, surgical sites and the reason for the surgical procedure (e.g., elective, emergent, trauma, gastrointestinal tract), current treatments, and diagnosis. This first step, if performed carefully and thoughtfully, will indicate the direction the doctor should take to investigate the cause of the fever. Second, a directed physical examination is performed to look for clues and/or confirmation of a suspected source. Only after these two steps have been taken should consideration be given to ordering diagnostic studies. Undirected blanket ordering of laboratory tests, random cultures, and radiographs are appropriate only in very specific circumstances (e.g., patients on prolonged mechanical ventilation, those who are immunosuppressed, or those with indwelling catheters or monitoring devices). For the majority of postoperative surgical patients, a selective approach to confirmatory testing is cost-efficient, effective, and high-quality medical practice. Once the diagnosis is established, appropriate therapeutic steps can be taken.

PERIOPERATIVE SAFETY

In 2000, the Institute of Medicine (IOM) issued a report, *To Err is Human*, which looked at population-based studies of medical error. The report concluded that between 44,000 and 98,000 Americans die yearly in hospitals from medical mistakes. This report brought the issue of medical safety to the forefront of our national consciousness. A cross-section of stakeholders within the health care system, from government policy developers (e.g., the Center for Medicare and Medicaid Services) to business (e.g., the Leapfrog Group), to regulators (e.g., Joint Commission on the Accreditation of Healthcare Organizations), as well as individual practitioners and their professional bodies (e.g., the American College of Surgeons), took note and began to approach the problem of patient safety from a more scientific and systems-based perspective. In 2006, the

National Quality Forum published a list of “never events,” which are listed in Table 1-5. The medical community has relied heavily on Crew Resource Management strategies in designing systems to minimize error, and, if error should occur, generate useful (rather than accusatory or recriminative) discussion. Principles such as standardization of care, structured handoffs, simplification, use of forcing functions (e.g., computer order entry), avoiding reliance on memory, timeouts, and use of checklists prior to procedures have helped reduce the volume of medical error. The U.S. Department of Veterans Affairs originally developed the National Surgical Quality Improvement Program (NSQIP), which has been adopted by the American College of Surgeons. NSQIP provides to each surgeon risk-adjusted outcome data. This has in turn led to reductions in complication rates and in mortality. An Institute for Healthcare Improvement 100,000 Lives campaign enlisted 3,100 hospitals to implement six new proven safe practices:

TABLE 1-5 Events That Must Never Occur
Surgical Events
Surgery performed on the wrong body part
Surgery performed on the wrong patient
Wrong surgical procedure on a patient
Retention of a foreign object in a patient after surgery or other procedure
Intraoperative or immediate postoperative death in a normal healthy patient
Product or Device Events
Patient death or serious disability associated with the use of contaminated drugs, devices, or biologics provided by the health care facility
Patient death or serious disability associated with the use or function of a device in patient care in which the device is used or functions other than as intended
Patient death or serious disability associated with intravascular air embolism that occurs while being cared for in a health care facility
Patient Protection Events
Infant discharged to the wrong person
Patient death or serious disability associated with patient disappearance for more than 4 hr
Patient suicide, or attempted suicide resulting in serious disability, while being cared for in a health care facility
Care Management Events
Patient death or serious disability associated with a medication error
Patient death or serious disability associated with a hemolytic reaction due to the administration of ABO-incompatible blood or blood products (transfusion of the wrong blood type)
Maternal death or serious disability associated with labor or delivery on a low-risk pregnancy while being cared for in a health care facility
Patient death or serious disability associated with hypoglycemia, the onset of which occurs while the patient is being cared for in a health care facility
Death or serious disability (kernicterus) associated with failure to identify and treat jaundice in newborns
Stage 3 or 4 pressure ulcers acquired after admission to a health care facility
Patient death or serious disability due to spinal manipulative therapy

Environmental Events
Patient death or serious disability associated with an electric shock while being cared for in a health care facility
Any incident in which a line designated for oxygen or other gas to be delivered to a patient contains the wrong gas or is contaminated by toxic substances
Patient death or serious disability associated with a burn incurred from any source while being cared for in a health care facility
Patient death associated with a fall while being cared for in a health care facility
Patient death or serious disability associated with the use of restraints or bedrails while being cared for in a health care facility
Criminal Events
Any instance of care ordered by or provided by someone impersonating as a physician, nurse, pharmacist, or other licensed health care provider
Abduction of a patient of any age
Sexual assault on a patient within or on the grounds of a health care facility
Death or significant injury of a patient or staff member resulting from a physical assault (i.e., battery) that occurs within or on the grounds of a health care facility

- Deploy Rapid Response Teams. . .at the first sign of patient decline.
- Deliver Reliable, Evidence-Based Care for Acute Myocardial Infarction. . .to prevent deaths from heart attack.
- Prevent Adverse Drug Events. . .by implementing medication reconciliation.
- Prevent Central Line Infections. . .by implementing a series of interdependent, scientifically grounded steps.
- Prevent Surgical-Site Infections. . .by reliably delivering the correct perioperative antibiotics at the proper time.
- Prevent Ventilator-Associated Pneumonia. . .by implementing a series of interdependent, scientifically grounded steps.

Implementation of these practices has been estimated to have resulted in approximately 122,000 lives saved. Finally, current approaches to team-based care emphasize clear communication with a tone of mutual respect in an atmosphere in which it is safe to call attention to error. A cornerstone of this approach is the recognition that no one individual can possibly singlehandedly possess the expertise to coordinate every aspect of a patient's care. The highly hierarchical model of health care delivery with the physician at its center is transitioning to a truly multi- and interdisciplinary model.

SUGGESTED READINGS

- Berrios-Torres SI, Umscheid CA, Bratzler DW, et al; Healthcare Infection Control Practices Advisory Committee. Centers for Disease Control and Prevention guideline for the prevention of surgical site infection, 2017. *JAMA Surg.* 2017;152(8):784–791.
- Committee on Standards and Practice Parameters; Apfelbaum JL, Connis RT, Nickinovich DG; American Society of Anesthesiologists Task Force on Preanesthesia Evaluation, et al. Practice advisory for

preanesthesia evaluation: an updated report by the American Society of Anesthesiologists Task Force on Preanesthesia Evaluation. *Anesthesiology*. 2012;116(3):522-538.

Fleisher LA, Fleischmann KE, Auerbach AD, et al; American College of Cardiology; American Heart Association. 2014 ACC/AHA guideline on perioperative cardiovascular evaluation and management of patients undergoing noncardiac surgery: a report of the American College of Cardiology/American Heart Association Task Force on practice guidelines. *J Am Coll Cardiol*. 2014;64(22):e77-e137.

Sample Questions

Questions

Choose the best answer for each question.

1. A 47-year-old woman is scheduled for elective laparoscopic cholecystectomy to treat symptomatic cholelithiasis. She is post menopausal and takes a proton pump inhibitor for reflux symptoms and a thiazide diuretic for nonpitting edema of her lower extremities. She is otherwise healthy and is referred by her primary care provider after an evaluation of typical right upper quadrant symptoms revealed the presence of gallstones on ultrasound. Which of the following would be appropriate for her preoperative evaluation?
 - A. Analysis of her hemoglobin concentration.
 - B. Urinalysis.
 - C. Serum electrolyte concentration measurement.
 - D. Scheduling a follow-up visit with the referring provider for clearance.
 - E. Chest x-ray.
2. A 72-year-old man who has previously undergone lower extremity revascularization for disabling claudication is being considered for carotid endarterectomy because of symptomatic 85% stenosis of his left internal carotid artery. He quit smoking 5 years ago after smoking one and a half packs per day for 50 years. He no longer has claudication symptoms, but he admits to minimal physical activity. He cannot go up a flight of stairs without experiencing dyspnea. All of the following should be considered except:
 - A. Electrocardiogram.
 - B. Chest x-ray.
 - C. Cardiac stress test.
 - D. Formal evaluation by a cardiologist.
 - E. Denying surgery given the excessive risk.
3. Which of the following is true regarding the pulmonary risk of a patient undergoing abdominal surgery for colon cancer and general anesthesia?
 - A. Higher ASA classifications appear to predict a higher risk of postoperative pulmonary complications.
 - B. Thromboprophylaxis is not indicated because the risks of bleeding outweigh the risk of venous

- thromboembolic events.
- C. Pulmonary function testing is indicated because of the risk of metastatic disease to the lung.
 - D. Atelectasis in the postoperative period would be unlikely in this patient.
 - E. Increased age, chronic lung disease, congestive heart failure, and long-term tobacco use do not appear to increase the risk of perioperative pulmonary complications.
4. Which of the following is an accurate statement regarding AKI?
- A. AKI is a common postoperative occurrence and usually does not result in permanent damage to the kidneys.
 - B. It is transitioned to the term CKD when the renal dysfunction persists for more than 6 months.
 - C. AKI is most commonly due to a prerenal cause.
 - D. AKI can be made more severe or prolonged by bleeding, hypovolemia, or improper medication dosages.
 - E. Dialysis is not indicated for the treatment of AKI even for intractable anemia, severe electrolyte imbalance, or volume overload resulting in congestive heart failure.
5. Patients with advanced liver disease are at an increased risk of mortality associated with surgery. All of the following are true regarding surgery in patients with advanced liver disease except:
- A. Hypoxemia is a contraindication to elective surgery in a patient with known liver disease.
 - B. A patient with a Childs-Pugh Class B cirrhosis has an approximately 40% risk of mortality associated with surgery and should not have the procedure unless it is an emergency.
 - C. A patient with a MELD score of 10 undergoing an elective knee replacement surgery has a 10% risk of mortality.
 - D. Large-volume ascites is an absolute contraindication to abdominal surgery and should be treated by TIPS procedure and salt restriction.
 - E. Serum bilirubin concentration must be measured to calculate both the Childs-Pugh Classification and the MELD score.

Answers and Explanations

1. Answer: C

Serum electrolyte concentration measurement is appropriate, given the use of a thiazide diuretic. Hemoglobin concentration and chest x-ray would be expected to yield little information that would change management. Clearance is an inaccurate term and should be avoided. Risk stratification by the referring provider, which is a more appropriate term, would not be needed in this patient. Urinalysis would not be needed because the procedure does not involve the genitourinary tract. For more information on this topic, please see the section on Preoperative Screening Tests and Consultations.

2. Answer: E

Denying surgery given the excessive risk. Although the patient does have substantial cardiac risk associated with surgery and anesthesia, the risks may be stratified and possibly mitigated by answers A

through D. The surgery should not be categorically denied because of the substantial risks of stroke. For more information on this topic, please see the section on Cardiac Evaluation.

3. Answer: A

Higher ASA classifications appear to predict a higher risk of postoperative pulmonary complications. Thromboprophylaxis is important in all patients unless specifically contraindicated. This patient's risk for thrombotic events is elevated because of the planned procedure and the history of cancer. Metastatic lung disease should be identified prior to deciding on the need for pulmonary function tests and may alter treatment. Major abdominal surgery is a risk for the development of atelectasis. The listed patient-dependent factors do increase the risk of perioperative pulmonary complications. For more information on this topic, please see the section on Pulmonary Evaluation.

4. Answer: D

AKI can be made more severe or prolonged by bleeding, hypovolemia, or improper medication dosages. Although AKI usually does not result in permanent damage to the kidneys, it is not a common postoperative occurrence. If renal dysfunction persists for more than 3 months, it is termed CKD. Renal causes such as ATN are the most common factors for AKI. Dialysis is warranted for the listed reasons, even if it is not a prolonged or permanent need. For more information on this topic, please see the section on The Patient with Renal Dysfunction.

5. Answer: D

Large-volume ascites is an absolute contraindication to abdominal surgery and should be treated by TIPS procedure and salt restriction. Although large-volume ascites increases the risk of abdominal wall complications postoperatively and can impair ventilation, the fluid can be drained at surgery and managed as described. The fluid should be expected to accumulate in the first few days after surgery. Surgery can be done if otherwise indicated. For more information on this topic, please see the section on The Patient with Hepatic Dysfunction.

Fluids, Electrolytes, and Acid–Base Balance

Rahul J. Anand, James Gregory, and Joseph Iocono

NORMAL PHYSIOLOGY

Total Body Water and Compartments

Total body water (TBW) in the adult varies according to age, sex, and lean body mass. TBW is directly proportional to muscle mass and is partitioned into two main compartments. The intracellular fluid represents about two-thirds of TBW (40% of body weight), and the extracellular fluid (ECF) represents one-third. The ECF is further divided into the intravascular (1/3, or blood volume) and interstitial (2/3, or ISF) fluid spaces, which are in osmotic equilibrium with each other.

Sodium

Sodium and its related anions represent 97% of the osmotically active particles that are normally present in the ECF. The normal human needs 1 to 3 mEq/kg/day of this electrolyte. Extracellular osmolarity is estimated by the formula:

$$\text{Osmolarity} = 2 \times [\text{Na}^+] + [\text{glucose (mg/dL)} / 18] + [\text{blood urea nitrogen (BUN)} / 2.8],$$

where $[\text{Na}^+]$ is serum sodium concentration. Normal osmolarity is around 290 ± 10 mOsm/L.

Normal kidneys excrete sodium when intake is high to maintain homeostasis. Sodium resorption in exchange for potassium and hydrogen ion secretion in the distal tubules is a direct effect of the adrenal cortical hormone aldosterone. This action helps maintain both extracellular volume and osmolarity. Extracellular volume reduction causes renin release by the juxtaglomerular apparatus. Renin cleaves angiotensinogen to produce angiotensin I, which is then converted by angiotensin-converting enzyme (ACE) to angiotensin II, a potent stimulator of aldosterone secretion. Adrenocorticotrophic hormone (ACTH) can also stimulate aldosterone production. The secretion of aldosterone is suppressed by extracellular volume expansion, increased sodium concentration, and decreased potassium concentration. Antidiuretic hormone (ADH, vasopressin) is released from the posterior pituitary gland in a diurnal fashion, peaking between 2:00 and 4:00 AM, and to a lesser extent in the early afternoon. There is increased ADH secretion in response to decreased blood volume, increased plasma osmolarity, and angiotensin II. The production and release of ADH depends on the activity of intracranial osmoreceptors and volume receptors in the heart. ADH increases the

reabsorption of water from cells in distal convoluted tubules and collecting tubules. This effect modulates fluid volume and osmolarity in the body.

Potassium

Potassium is largely an intravascular electrolyte, with only 2% of the total body potassium in the ECF, leaving 98% in the intra cellular fluid (ICF). Usual potassium intake averages 100 mEq/day, but 95% is excreted in the urine and 5% is lost in feces and sweat. The normal human needs 0.5 to 1 mEq/kg/day of this electrolyte. In the kidney, most of the filtered potassium is resorbed in the proximal tubular system. Potassium excretion is directly related to the circulating levels of aldosterone, cellular and extracellular potassium content, and tubular urine flow rates. Acid–base disturbances also exert a significant influence.

FLUIDS AND ELECTROLYTES IN THE PERIOPERATIVE PERIOD

Fluid and electrolyte balance is maintained by the intake of adequate amounts of water, sodium, potassium, and chloride to balance daily obligatory losses. Intake is calculated to balance outputs of urine, stool water, sweat, and combined insensible losses from the lungs and skin. This is called *maintenance fluid*. Given the average normal daily fluid and electrolyte losses, this makes 5% dextrose in 1/2 normal saline (D5 1/2 NS) with 20 mEq KCl an ideal maintenance fluid (Table 2-1). The fluids chosen to replace ongoing losses (replacement fluids) should reflect the composition of the losses as much as possible (Table 2-2). Patients who have experienced excessive losses or are in shock require resuscitation fluids. These fluids approximate the ECF.

TABLE 2-1 Composition of Commonly Used Intravenous Solutions

	Glucose (g/L)	Na ⁺ (mEq/L)	K ⁺ (mEq/L)	Cl ⁻ (mEq/L)	Lactate ^a (mEq/L)	Ca ⁺⁺ (mEq/L)
0.9% Sodium chloride (“normal” saline)		154		154		
Lactated Ringer’s solution		130	4.0	109	28	3.0
5% Dextrose water	50					
5% Dextrose in 0.45% sodium chloride	50	77		77		
3% Sodium chloride		513		513		

^aConverted to bicarbonate.

TABLE 2-2 Composition of Normal Body Fluids (mEq)

Fluid	Na ⁺	K ⁺	Cl ⁻	HCO ₃ ⁻
Plasma	135–150	3.5–5.0	98–106	22–30
Stomach	10–150	4–12	120–160	0
Bile	120–170	3–12	80–120	30–40

Pancreas	135–150	3.5–5.0	60–100	35–110
Small intestine	80–150	2–8	70–130	20–40
Colon	50–100	10–30	80–120	25–30
Perspiration	30–50	5	30–50	0

The composition of most gastrointestinal fluids and of perspiration varies according to the rate of secretion.

Fluid, electrolyte, and acid–base imbalances must be identified and treated promptly in patients who are acutely ill. This requirement is even more important in patients who need an urgent operation. The admitting history and physical examination should clarify the extent of the deficit, and appropriate directed laboratory data should be obtained immediately.

Isotonic vascular volume depletion caused by fluid sequestered into interstitial space—as seen in sepsis or locally such as with peritonitis (bacterial or chemical), intestinal obstruction, extensive soft tissue inflammation or trauma—is common. “Third spacing” is sometimes used to refer to this sequestration. These fluid shifts effectively reduce intravascular volumes and must be replaced promptly. Hemodynamic changes (tachycardia, narrowed pulse pressure, hypotension), decreasing urine output (<0.5 mL/kg/hour), and laboratory evidence of isotonic volume contraction (rising hematocrit and serum BUN-to-creatinine ratio $>20:1$, urine sodium concentrations <20 mEq/L) make it clear that the losses are significant. Fluid resuscitation should be monitored by a correction of vital signs and improvement in urine output. Recently, the use of ultrasound to monitor inferior vena cava compressibility is also becoming popular.

During surgery, attention is focused on maintaining circulating volumes and adequate tissue perfusion. Crystalloid solutions are used initially to replace whole blood losses, but packed red blood cells may also be used. There is less evidence to support the use of colloid solutions. For patients who undergo major abdominal or thoracic surgery, lactated Ringer’s (LR) solution or normal saline solution (NSS) should be used to replace the isotonic fluid sequestered in injured tissue.

In the immediate postoperative period, the fluid, electrolyte, and acid–base needs of the patient are related to the need for ongoing resuscitation (iso-osmolar fluids), replacement (loss-specific fluids), and maintenance (daily losses). The fluid needs of the postoperative patient depend on the type and acuity of the procedure. Fluid and electrolyte needs for individual patients are calculated on the basis of the requirements of each of these categories. A guideline frequently cited in the literature for estimating normal daily fluid requirements is the 4:2:1 rule, which states that for normal maintenance fluids per hour, 4 mL are given for the first 10 kg, 2 mL for the second 10 kg, and 1 mL for the remainder of the weight.

The need for further resuscitation may be increased because of the fluid sequestered in injured tissue or because of vasoactive losses. When the need for ongoing resuscitation occurs in patients with clinical conditions that might affect fluid balance, such as deficiencies in cardiac, renal, or pulmonary function, additional invasive central venous pressure [CVP] or noninvasive (ultrasound) monitoring may be warranted. Hypervolemia increases demands on cardiac function. Fluid accumulation in the lungs may predispose patients to pneumonia, respiratory failure, pleural effusions, and pulmonary edema. Gastrointestinal motility may be inhibited, prolonging postoperative ileus. Excess interstitial fluid may also reduce tissue oxygenation with implications for wound (anastomotic) healing.

Volume Depletion

Volume depletion may be caused by acute blood loss, ECF loss, or TBW reductions. For the most part, losses from the gastrointestinal tract are from vomiting, diarrhea, nasogastric suction, or enteric fistulas, resulting in ECF volume depletion. Most fluids from the gastrointestinal tract are isotonic and, therefore, can be replaced with NS or LR. Gastric losses usually result in an initial metabolic alkalosis. The resulting hypochloremic, hypokalemic metabolic alkalosis (contraction alkalosis) needs to be treated with a higher chloride solution such as NS.

Excess urinary loss of water and electrolytes can lead to volume depletion, as is seen with diuretic therapy, high-output renal failure, or osmotic diuresis associated with nonelectrolyte hyperosmolar solute loading (e.g., hyperglycemia or mannitol). Finally, there are volume depletions involving losses of water and excess of solute. These losses include excessive free water excretion associated with the primary deficiencies of ADH, including diabetes insipidus. Diabetes insipidus can be either from severe head injury or from nephrogenic causes. These hypotonic losses create a hypernatremic hyperosmolar state in the extracellular compartment that draws water from the cell. From the resulting high urine output, hypotension is a late effect. Volume loss due to hemorrhage and the resulting hypotension are more fully explained in Chapter 5.

Volume loss from the extracellular space is usually more rapid than loss from the intracellular space. Neurologic and cardiovascular signs are more prominent with acute losses, whereas tissue signs may not be evident for up to 24 hours. In acute circumstances, changes in hemodynamic parameters will precede changes in renal perfusion. When faced with decreased urine output secondary to hypovolemia, the fractional excretion of sodium (Fe_{Na}) can be used to distinguish between prerenal and renal causes of low urine output:

$$Fe_{Na} = [(U_{Na} \times P_{CR}) / (P_{Na} \times U_{Cr}) \times 100].$$

A Fe_{Na} of <1% is characteristic of prerenal azotemia, whereas >2% is most common with renal injury. In acute renal failure, U_{Na} usually increases to >40 mEq/L because renal tubular absorption of sodium is impaired.

The presence of orthostatic hypotension should raise a suspicion of intravascular depletion.

Isotonic extracellular deficits caused by intestinal, biliary, pancreatic, or third space losses are best treated with LR or NS if hyperchloremia is not a problem. For high-volume resuscitation, bear in mind that smaller-gauge intravenous (IV) needles restrict the amount of fluid that can be given rapidly. Poiseuille's law states that the amount of resistance to flow through a system is dependent on the radius to the fourth power ($R = \eta L / \pi r^4$). A "large-bore" IV is a 16-gauge IV. LR or NS can be used for high-volume resuscitation, and attention should be paid to avoiding hyperchloremia. Determination of the end points of resuscitation continues to be debated. Vital signs such as pulse, blood pressure, and urine output can be used; adequate urine output is >0.5 mL/kg/hour in adults or 1.0 mL/kg/hour or children. In the critically ill, invasive or ultrasound monitoring can be used.

Volume Excess

Volume excess, for any or all fluid compartments, can occur from abnormal fluid retention, excessive or

inappropriate fluid intake, or a combination of both. The clinical presentation of extracellular volume excess may range from simple weight gain, small decreases in hemoglobin (signifying hemodilution), modest elevation of peripheral and CVP, and dependent sacral or lower extremity edema to extreme changes such as congestive heart failure, pleural effusions, pulmonary edema, anasarca, and hepatomegaly.

Treatment is adjusted according to the severity and rate of development of fluid compartment changes and related clinical findings. If it is determined that the patient has an increase in all fluid compartments, treatment might be as simple as fluid or sodium restriction. If symptoms are severe, the patient may need diuresis along with a replacement of potassium losses. If the patient is thought to have a vascular volume deficit, then careful replacement with crystalloid or blood products may be needed, even though the patient has peripheral edema suggesting an increase in TBW. Treatment should also be specific to the organ system or systems affected and should be instituted according to appropriate guidelines for treating those diseases.

Disorders of Sodium Balance

The sodium ion is the principal solute that determines ECF osmolarity and fluid volume balance in the body. An increase in extracellular sodium concentration creates an osmotic gradient that draws water out of cells. A decrease in extracellular sodium concentration does the reverse. The disorders of sodium balance are usually associated with the disorders of fluid balance.

Hyponatremia

Hyponatremia results from the presence of excess body water relative to total body sodium and the failure of the kidneys to excrete the excess water. Serum sodium concentration does not always reflect true total body sodium content, or even osmolarity. For example, total body sodium may be increased in patients with chronic cardiac, hepatic, or renal disease, but hyponatremia persists because of a proportionally greater increase in water.

Hyponatremia may be associated with decreased, increased, or normal ECF volume, and each requires a different approach to correct the abnormality. In surgical patients, dilutional hyponatremia occurs most commonly when hypotonic fluids are used to replace significant isotonic gastrointestinal or third space losses. Artificially, very low serum sodium values are seen in the presence of severe hyperglycemia and hypertriglyceridemia, or after IV infusion of lipids. Hyponatremia has also been associated with necrotizing soft tissue infections.

The primary clinical manifestations of hyponatremia are the signs and symptoms of central nervous system dysfunction because of cerebral and spinal cord swelling. Neurologic disturbances occur as a result. Serum sodium between 130 and 120 mEq/L may cause irritability, weakness, fatigue, increased deep-tendon reflexes, and muscle twitches if the hyponatremia developed rapidly. If left untreated, severe hyponatremia may lead to seizures, coma, areflexia, and death.

In diagnosing hyponatremia, serum and urine sodium, serum and urine osmolality, and pH may be assessed. Blood tests can exclude associated electrolyte abnormalities (e.g., hyperglycemia, liver diseases, acid–base disorders). Volume status must be assessed by accurate history and physical examination.

The treatment of hyponatremia depends on the cause, severity, and nature of any associated volume abnormality. Psychogenic polydipsia is treated with water restriction. Most asymptomatic dilutional

hyponatremia that is iatrogenically induced in the perioperative period is treated by simple fluid restriction. Thiazide diuretics cause hyponatremia by blocking the resorption of sodium and chloride in the cortical-diluting segment. The best treatment for this condition is discontinuation of the diuretic. Chronic hyponatremia correction must be done slowly. Disorders that involve total body sodium excess, in addition to disproportionate volume excess, are treated by a restriction of both sodium and water. Hyponatremia associated with volume contraction is treated with combined sodium and volume repletion, usually with NSS or LR solution. The rate of repletion is dictated by the degree of volume deficit.

Hypertonic saline solutions (2% or higher) are indicated *only* when hyponatremia causes life-threatening neurologic disturbances. To estimate the amount of sodium needed to correct the serum deficit, multiply the decrease in serum sodium (in milliequivalents) by TBW (in liters) as a percentage of total body weight:

$$\text{mEq Na}^+ \text{ needed} = (140 - \text{measured serum Na}^+) \times \text{TBW},$$

where TBW = estimated % of body water $\times$ body weight (kg). No more than one-half of the total calculated amount of sodium is given in the first 12 to 18 hours, and it is given at a maximum rate of 12 mEq/L of concentration per 24 hours to avoid central pontine myelinolysis.

The prognosis of hyponatremia usually depends on the prognosis of the underlying condition. Severe neurologic symptoms may have irreversible sequelae.

Hypernatremia

Hypernatremia results from excess body sodium content relative to body water. Clinically significant hypernatremia, serum sodium >150 mEq/L, can be lethal if it is allowed to progress unchecked. Hypernatremia may result from the loss of water alone (e.g., hypothalamic abnormalities, nonreplaced insensible losses), from the loss of water and salt together (gastrointestinal losses, osmotic diuresis, excessive diuretic use, central or nephrogenic diabetes insipidus, burns, excessive sweating), as a side effect of many drugs, or from increased total body sodium without any water loss (Cushing's syndrome, hyperaldosteronism, ectopic production of ACTH, iatrogenic sodium administration, ingestion of seawater). Severe hypernatremia occurs only in situations in which a person cannot obtain water (infancy, disability, altered mental states).

The pathophysiologic consequences of hypernatremia reflect both extracellular volume losses and cellular dehydration that result from water shifts in response to osmotic pressure. The severity of the clinical manifestation is directly related to both the degree of hypernatremia and the rapidity with which it develops. Serum sodium concentrations >160 mEq/L may be associated with the signs and symptoms of dehydration, decreased tissue turgor, oliguria, fever, and tachycardia. The signs and symptoms also include those of neuromuscular and neurologic disorders, from twitching, restlessness, and weakness, to delirium, coma, seizures, and death. Intracranial hemorrhage is a common postmortem finding in patients who die of hypernatremia.

The treatment of hypernatremia consists of correcting the relative or absolute water deficit. If deficits are modest, they can be replaced orally or with IV D5W. If deficits are more severe, the TBW deficit is calculated according to the formula to estimate total body sodium. The relative water deficit (in liters) is equal to the milliequivalent change in serum $\text{Na}^+/140$. The water must be replaced slowly, with no more than one-half given over the first 12 to 24 hours. For pure water loss, D5W is infused intravenously.

The process of reversing hyponatremia requires close monitoring. If water is replaced too rapidly, osmotic shifts can produce cellular edema. Brain cells accumulate intracellular solute slowly in response to slowly developing extracellular hypertonicity. A sudden decrease in extracellular osmolarity leads to a rapid swelling of brain cells, causing serious neurologic dysfunction.

Disorders of Potassium Balance

As the principal intracellular cation, potassium is a major determinant of intracellular volume. It is a significant cofactor in cellular metabolism. Extracellular potassium plays an important role in neuromuscular function.

Hypokalemia

Hypokalemia is defined as a serum potassium <3.5 mEq/L and may reflect deficiency that results from inadequate intake, gastrointestinal tract losses, or renal losses. Hypokalemia may also reflect shifts from the extracellular to the intracellular compartment (e.g., insulin administration or alkalosis). Gastrointestinal losses can be major factors in hypokalemia. The highest gastrointestinal concentrations of potassium are found in the colon and the rectum. Prolonged vomiting or nasogastric aspiration causes hypokalemia through a combination of factors. In addition to the loss of potassium in the gastric fluid, the loss of hydrogen and chloride ions produces hypochloremic hypokalemia metabolic alkalosis. The increase in extracellular pH causes movement of potassium into the cells, which makes the hypokalemia worse. Paradoxical aciduria can contribute to the “contraction alkalosis” that ensues.

Hypokalemia usually does not become clinically significant until serum potassium decreases to <3.0 mEq/L. Hypokalemia may cause neuromuscular symptoms such as skeletal muscle weakness, fatigue, paresthesias, paralysis, and rhabdomyolysis. Deep-tendon reflexes may be diminished or absent. Other symptoms include anorexia, polyuria, and nausea and vomiting associated with paralytic ileus. Total body potassium depletion produces cellular atrophy and negative nitrogen balance. Renal tubular function is impaired, which may result in polyuria and polydipsia because of reduced concentrating ability. Progressive electrocardiogram (ECG) abnormalities include low-voltage, flattened, or inverted T waves, with prominent U waves, depressed S-T segments, prolonged P-R intervals, and widened QRS complexes. A rapid decrease in serum potassium may lead to cardiac arrest.

If the deficiency is mild and the cause is clear from the history, serum potassium may be the only test required. Digoxin level should be measured when pertinent. If hypokalemia is more severe or refractory to treatment, other serum electrolytes, including calcium and magnesium, should be measured. The treatment of hypokalemia involves replacing potassium and correcting the underlying cause. Whenever possible, potassium is repleted orally. If the IV route is required, the rate should not exceed 10 mEq/hour, with the dose repeated as often as necessary to increase the serum level to ≥ 3.5 mEq/L. IV administration that is too rapid can cause hyperkalemia and fatal cardiac arrhythmias. Magnesium and calcium levels should be repleted concurrently.

Hyperkalemia

Hyperkalemia is a serum potassium level >5.0 mEq/L, and the etiology is usually multifactorial. Endogenous loading can result from excessive intake in a patient with renal insufficiency, or it can occur post transfusion.

Endogenous loading occurs whenever large amounts of intracellular potassium are released into the extracellular space (as in crush injuries, hemolysis, lysis, and the absorption of large hematomas, and in the catabolism of fat and muscle tissue). Hyperkalemia can also be caused by decreased renal excretion. Shifts of potassium from the intracellular to the extracellular compartment also cause hyperkalemia (e.g., acute metabolic or respiratory acidosis, insulin deficiency, therapy with digitalis and related cardiotonic agents).

Numerous drugs may cause hyperkalemia. Impaired renal excretion can be caused by diuretics (e.g., spironolactone, triamterene, amiloride) and by nonsteroidal anti-inflammatory drugs, β -adrenergic antagonists, and ACE inhibitors. Digitalis preparations, arginine, β -adrenergic antagonists, and some poisons can also cause shifts of potassium out of the intracellular compartment, raising the serum level.

Although hyperkalemia causes peripheral muscle weakness that ultimately progresses to respiratory paralysis, the most important signs and symptoms are cardiac. The first ECG abnormality is peaked T waves, at serum concentrations between 6.0 and 7.0 mEq/L. Further elevations produce multiple ECG abnormalities. At elevations >8.0 mEq/L, ventricular fibrillation and cardiac arrest are possible. Diagnosis is made by measuring the serum potassium level. If spurious hyperkalemia is suspected, blood should be redrawn, but the treatment of a very high serum potassium level should not be delayed while waiting for results.

The primary goal of the treatment of hyperkalemia is to reduce serum potassium to levels that are not life-threatening. In mild hyperkalemia (<6 mEq/L), the simplest measures are to restrict potassium intake, eliminate causes such as potassium-sparing diuretics, and treat fluid volume or acid-base disorders. Potassium-wasting diuretics may be administered, and hormone deficiencies may be replaced. For higher potassium levels, 10 units of insulin are administered intravenously along with 25 g of glucose intravenously over 5 minutes. This therapy shifts potassium from the extracellular to the intracellular compartment. A similar shift may be created by administering bicarbonate. These compartments shifts last only a few hours. Sodium polystyrene sulfonate (Kayexalate), a cation-exchange resin, administered orally or rectally actually removes potassium from the body. Patients with evidence of cardiac toxicity should be treated with IV calcium gluconate given slowly over 5 minutes to reduce cardiac muscle electrical excitability. Hemodialysis and peritoneal dialysis also remove potassium from the body and may be necessary in patients with renal failure.

Hyperkalemia itself does not affect recovery from illness or surgery, and it is usually correctable. Cardiac events caused by hyperkalemia may be fatal if the hyperkalemia and its effects are not promptly treated.

Disorders of Calcium Balance

The normal range of total serum calcium is 8.0 to 10.5 mg/dL, and that of ionized calcium is 4.75 to 5.30 mg/dL. Most bound calcium is bound to albumin, and total serum calcium is dependent on serum albumin. Ionized calcium is a more accurate indicator of physiologic activity than total calcium. Overall calcium homeostasis, largely regulated by parathyroid hormone (PTH), is the result of intestinal absorption, renal excretion, and calcium exchange between bone and the ECF.

Hypocalcemia

Hypocalcemia is defined as total serum calcium <8 mg/dL. It is seen in many conditions common to surgical

patients, several of which are acute problems. It is often seen in acute pancreatitis. Inadequate intestinal absorption of calcium may result from inflammatory bowel disease, pancreatic exocrine dysfunction, or malabsorption syndromes. Excessive fluid losses from chronic diarrhea or pancreatic or intestinal fistulas may also seriously deplete extracellular calcium. Low serum calcium levels are seen with severe soft tissue infections, such as necrotizing fasciitis. Artifactual hypocalcemia is seen when serum albumin is low and total calcium, rather than ionized calcium, is measured. Vitamin D deficiency may result from synthetic failure in renal or hepatic disease, or from conversion to inactive metabolites caused by drugs such as phenytoin and phenobarbital. Hypocalcemia can also occur after blood transfusion as a result of citrate binding and dilution.

Another way to classify hypocalcemia is according to its relation to PTH, which may be (1) deficient or absent (e.g., hypomagnesemia, any type of true hypoparathyroidism), (2) ineffective (e.g., vitamin D disorders, chronic renal failure, pseudohypoparathyroidism), or (3) overwhelmed (e.g., hyperphosphatemia).

The early symptoms of hypocalcemia include circumoral tingling, numbness and tingling of the fingertips, and muscle cramps. Hyperactive deep-tendon reflexes develop, with a Chvostek's sign (unilateral facial spasm when the facial nerve on the side is lightly tapped), tetany, and Trousseau sign (carpopedal spasm), eventually progressing to seizures. The patient may be confused or depressed. Prolonged Q-T intervals are seen on ECG.

Diagnosis is made by measuring serum calcium, along with serum potassium, magnesium, phosphate, and alkaline phosphatase. During physical examination, a search should be made for a transverse surgical scar on the anterior neck, which would suggest previous thyroidectomy or parathyroidectomy.

The treatment of symptomatic hypocalcemia is directed at correcting the calcium deficit, normalizing the relation between ionized and protein-bound calcium by correcting acid-base disorders, and treating the underlying causes. When the need for correction is urgent (e.g., severe, highly symptomatic hypocalcemia), calcium gluconate or calcium chloride is infused. Vitamin D supplements may be needed; the high doses required in hypoparathyroidism may be reduced if urinary calcium loss is decreased with thiazide diuretics.

Hypercalcemia

Hypercalcemia is defined as serum calcium >10.5 mg/dL. In surgical patients, primary and secondary hyperparathyroidism and metastatic breast cancer are among the common causes. Malignancies cause hypercalcemia both by bony involvement and by the secretion of PTH-like substances that affect calcium metabolism. Malignancies that are sufficiently advanced to cause hypercalcemia are usually symptomatic. The mobilization of calcium from bone in bedridden patients can cause mild, asymptomatic hypercalcemia.

The initial clinical manifestations of hypercalcemia are nonspecific: weakness, fatigue, anorexia, nausea, and vomiting. As serum calcium increases, severe headaches, diffuse musculoskeletal pain, polyuria, and polydipsia develop.

The combination of decreased oral intake, vomiting, and polyuria leads to hypovolemia and dehydration, which may become pronounced. The ECG shows shortened Q-T intervals and widened T waves. With normal or elevated phosphate, calcification may develop in the kidneys as well as in unusual locations (e.g., heart, skin). Pancreatitis and renal failure may develop as well. The renal failure has multiple causes, including volume depletion, nephrocalcinosis, and the deposition of nephrotoxic myeloma proteins or light chains. When serum calcium increases to 15 mg/dL and above, confusion and depression progress to somnolence,

stupor, and coma. This degree of hypercalcemia results in death unless it is corrected promptly.

The presence of symptomatic bone metastasis may be the initial presentation of some malignancies, such as those originating in the prostate or breast.

Initially, calcium intake is restricted, hydration status is improved, and urinary calcium excretion is increased. If the patient is symptomatic or the calcium level is high, the patient should be hospitalized. Large volumes of IV NS or 1/2 NS are infused. Loop diuretics enhance calcium excretion. Great care must be taken during the process of vigorous hydration and diuresis, with close monitoring. Oral or IV phosphate supplements are sometimes used to form complexes with ionized calcium. Given intravenously, these supplements may produce a precipitous decrease in serum calcium.

Disorders of Magnesium Balance

Magnesium plays an important role in metabolism because it is a cofactor for many enzymes.

Hypomagnesemia

Hypomagnesemia is common in surgical patients, particularly the elderly, who are often in a starvation state, are experiencing gastrointestinal loss, or have absorption defects. Severe hypomagnesemia also produces severe hypocalcemia by decreasing PTH secretion and by an apparent skeletal resistance and an impaired renal response.

The most common cause of hypomagnesemia is dietary deficiency combined with gastrointestinal losses and deficiencies in other elements. Other causes include chronic alcoholism, malabsorption, acute pancreatitis, improperly constituted parenteral nutrition, and endocrine disorders. Hypomagnesemia also occurs as a side effect of many therapeutic drugs.

Magnesium affects neuromuscular function. Symptoms develop insidiously, first as nonspecific systemic symptoms that include nausea, vomiting, anorexia, weakness, and lethargy. Neuromuscular symptoms including muscle cramps, fasciculations, tetany, carpopedal spasm, paresthesias, irritability, inattention and confusion, and cardiac arrhythmias follow. Diagnosis is made by testing serum values.

Primary attention must be given to correcting the cause. If hypomagnesemia is mild and does not result from an absorptive defect, oral supplements are given. If it is moderate or severe, then it is treated with IV magnesium sulfate.

Hypermagnesemia

Clinically significant hypermagnesemia is rare, especially if renal function is normal. Hypermagnesemia can result from renal failure, dehydration, severe metabolic acidosis, adrenal insufficiency, familial benign hypocalciuric hypercalcemia, or overdosage with magnesium salts in cathartics. In addition, in either mother or newborn, it can occur after the treatment of eclampsia. It also occurs in patients with renal failure who use magnesium-containing antacids. Renal excretion is decreased in metabolic alkalosis.

Symptomatic hypermagnesemia follows a progressive pattern, with increasing neuromuscular and central nervous system abnormalities as the serum level increases. Initial nausea is superseded by lethargy, weakness, hypoventilation, and decreased deep-tendon reflexes. The condition then progresses to hypotension and bradycardia, skeletal muscle paralysis, respiratory depression, coma, and death. Diagnosis is made by testing

serum values.

Mild hypermagnesemia is treated with oral hydration and by controlling magnesium intake. Severe symptoms are reversed temporarily by IV calcium, and the magnesium excess is treated with hydration and diuretics, or hemodialysis.

Disorders of Phosphate Balance

Phosphorus is a component of all body tissues, and it participates in virtually all metabolic processes. The intestine, influenced by vitamin D, absorbs approximately 70% of ingested soluble phosphorus. The normal range of serum phosphate is 2.5 to 4.5 mg/dL.

Hypophosphatemia

Hypophosphatemia is common in surgical patients. When phosphorus is deficient, there are also losses of potassium and magnesium, the other two major elements in cells. The causes of hypophosphatemia are categorized as (1) inadequate uptake as a result of inadequate dietary intake, malabsorption, gastrointestinal losses, prolonged antacid use, improperly constituted parenteral nutrition, or vitamin D deficiency; (2) increased renal excretion as a result of diuretic use, hypovolemia, corticoid therapy, hyperaldosteronism, syndrome of inappropriate secretion of antidiuretic hormone, or hyperparathyroidism; or (3) compartmental shifts as a result of hormones, nutrients that stimulate insulin release, the treatment of diabetic ketoacidosis, recovery from hypometabolic states, rapidly growing malignancies, or respiratory alkalosis. It is also seen in chronic alcoholism, in burns, and after parathyroidectomy or renal transplantation.

Severe phosphorous deficiency causes anorexia, dizziness, osteomalacia, severe congestive cardiomyopathy, proximal muscle weakness, visual defects, ascending paralysis, hemolytic anemia, and respiratory failure. Inability to wean from the ventilator can be seen in critically ill patients with hypophosphatemia. Leukocyte and erythrocyte malfunction, rhabdomyolysis, hypercalciuria, and severe hypocalcemia are also seen. Central nervous system dysfunction occurs and can progress to seizures, coma, and death. Diagnosis is made by testing serum values.

Severe hypophosphatemia should prompt an aggressive search for and treatment of the cause. Phosphate salts may be given orally or intravenously. Other associated electrolyte abnormalities must also be treated. Diuretics may be withdrawn. VIPomas should be surgically removed. Repletion of phosphorus corrects or decreases most abnormalities. Respiratory failure may not be reversed completely, and the ultimate outcome is likely to depend on the prognosis of the underlying deficiency.

Hyperphosphatemia

Hyperphosphatemia is relatively common in adults and is seen even in the presence of total body phosphate deficiency. The causes of hyperphosphatemia are categorized as (1) decreased renal excretion; (2) increased intestinal absorption as a result of sarcoidosis or tuberculosis (both of which produce vitamin D), or excess phosphate or vitamin D ingestion; (3) iatrogenic, as a result of IV infusion of phosphate-containing fluids; or (4) shifts from the intracellular to the extracellular compartment as a result of acidotic states, tumor lysis, hemolytic anemia, thyrotoxicosis, or rhabdomyolysis.

Hyperphosphatemia is associated with no symptoms, although in the presence of severe hypercalcemia,

renal failure, or vitamin D intoxication, it may be accompanied by a deposition of calcium phosphate in abnormal locations. It is diagnosed by testing serum values.

Aluminum-based antacids decrease absorption by binding phosphate, and diuretics increase the rate of urinary phosphate excretion. Dialysis is used in patients with renal failure. It is often unnecessary to treat hyperphosphatemia, except by correcting excess intake and addressing associated problems.

Disorders of Acid–Base Balance

The pH disorders of blood can be grouped into two broad categories: respiratory and metabolic. Respiratory acid–base disorders are disorders of PaCO_2 . Metabolic acid–base disorders are disorders of bicarbonate. An arterial blood pH that is <7.35 signifies acidemia, whereas $\text{pH} >7.45$ signifies alkalemia. The normal limits of PaCO_2 are 37 to 45 mm Hg. An arterial PaCO_2 that is elevated above the normal range produces a respiratory acidosis. Respiratory alkalosis occurs if the PaCO_2 is below the normal range.

Bicarbonate concentration normally varies between 22 and 26 mEq/L. A plasma HCO_3^- concentration that is <22 mEq/L is defined as metabolic acidosis. Metabolic alkalosis is present when the bicarbonate level is above normal (26 mEq/L).

Simple acid–base disorders occur when there is a primary change either in the bicarbonate concentration or in the PaCO_2 with an appropriate (normal) secondary change in the other parameter, as illustrated in the following equation:



Normally, the CO_2 that is produced is eliminated rapidly by the lungs.

The presence of an isolated acid–base disorder is unusual. With normal kidney and lung function, compensation occurs. As a result, many disorders of acid–base are mixed. Two rules are helpful in assessing the degree to which the respiratory or bicarbonate component contributes to the change in pH.

1. An acute change in PaCO_2 of 10 mm Hg is associated with a reciprocal change of 0.08 pH units from baseline pH.
2. An acute change in HCO_3^- of 10 mEq/L is associated with a direct change of 0.16 pH units from baseline pH.

Respiratory Acidosis

Respiratory acidosis is the result of retention of CO_2 because of pulmonary alveolar hypoventilation. It can be acute or chronic. Acute causes are typically respiratory depression or caused by reduced respiratory effort. Chronic respiratory acidosis is most often caused by advanced lung disease such as chronic obstructive pulmonary disease. This results in a compensated hypoventilation and can be well tolerated.

The acid–base disorder has a primary respiratory cause if the PaCO_2 is abnormal and the PaCO_2 and pH change in opposite directions. The clinical consequences of acute respiratory acidosis are caused by hypercapnia and the accompanying hypoxia. With more severe elevations of PaCO_2 levels, confusion, somnolence, and ultimately coma can occur as a result of CO_2 narcosis. In combination with hypoxemia, cardiovascular dysfunction can occur, which may result in cardiac arrest and death. In patients with chronic hypoventilation and respiratory acidosis, the major threat is CO_2 narcosis. In chronic compensated respiratory

acidosis, the stimulus to breathe is hypoxia, not hydrogen ion concentration in arterial blood. By adding oxygen, the stimulus to breathe is removed, and CO₂ narcosis ensues.

The treatment of respiratory acidosis requires the identification and correction of the underlying cause of reduced alveolar ventilation while maintaining oxygenation. This may be as simple as administering supplemental oxygen, or by instituting mechanical ventilation or simply improving pain control, because many patients have enough postoperative pain that their breathing is inhibited. Acute hypercapnia should not be overcorrected. An abrupt decrease in PaCO₂ below normal levels can cause cerebral vasoconstriction and decrease cerebral blood flow, particularly in patients with acute brain injury.

Metabolic Acidosis

Metabolic acidosis can be acute or chronic. One cause of metabolic acidosis is loss of bicarbonate from the extracellular space. This may be due to diarrhea, intestinal fistula, biliary fistula, or pancreatic fistula. Chronic bicarbonate losses occur with renal dysfunction, ureterointestinal anastomosis, decreased mineralocorticoid activity, and the use of the diuretic acetazolamide, which is also a carbonic anhydrase inhibitor. In burn patients, the use of mafenide acetate, which is also a carbonic anhydrase inhibitor, can result in metabolic acidosis.

The second major cause of metabolic acidosis is an increased acid load. Lactic acidosis occurs with shock whether hypovolemic, hemorrhagic, septic, or cardiogenic, and is due to the production of lactic acid as the body responds to the insult with anaerobic metabolism and/or increased accumulation in tissue of metabolites due to reduced cellular clearance. Ketoacidosis that occurs with untreated hyperglycemia is another cause for metabolic acidosis, as is ingestion of toxins, including salicylates, methanol, and other toxins. Liver failure can result in metabolic acidosis when the liver decompensates to the point where lactate and citrate that are normally produced by the body cannot be metabolized. Renal failure can cause metabolic acidosis when the kidney fails to retain bicarbonate as a result of injury to the tubules.

Metabolic acidosis is the primary disorder if the pH is abnormal and the pH and the PaCO₂ change in the same direction. Respiratory compensation occurs with both acute and chronic metabolic acidosis. The determination of the anion gap will help distinguish the loss of bicarbonate from the presence of additional acids as the cause of metabolic acidosis. The anion gap is the difference between the serum sodium concentration and the sum of the bicarbonate and chloride concentrations in serum.

Normal anion gap is approximately 12 ± 3 mEq/L. With loss of bicarbonate, the chloride increases and the anion gap remains normal. With the addition of metabolic acids, the chloride levels do not increase and bicarbonate levels fall, thus causing an anion “gap.”

Identifying the underlying disorder causing metabolic acidosis and correcting it expeditiously are critical. Hypovolemia must be corrected, bleeding must be stopped, sepsis must be controlled, and/or cardiac function must be improved to improve tissue perfusion in order to satisfy cellular metabolic needs. The administration of bicarbonate without correcting the underlying problem will not return the pH to normal.

Respiratory Alkalosis

Respiratory alkalosis is present when an increase in pH is related to alveolar hyperventilation and a reduced PaCO₂. This is common in surgical patients and may be caused by apprehension, pain that does not impede respiratory effort, hypoxia, fever, brain injury, sepsis, and liver failure that results in elevated serum ammonia.

Hypocapnia is also common in patients who are mechanically ventilated. The compensatory mechanism for respiratory alkalosis is renal excretion of bicarbonate.

Acute respiratory alkalosis may appear similar to hypocalcemia with paresthesias, carpopedal spasm, and Chvostek sign. Potassium, magnesium and calcium, and phosphate metabolism are all disturbed in alkalotic states. The acute hypocarbia can also cause cerebral vasoconstriction and decreased cerebral blood flow.

In the spontaneously breathing patient, the treatment is aimed at correcting the underlying cause of the hyperventilation.

Metabolic Alkalosis

Metabolic alkalosis occurs when the pH is elevated in association with an elevated serum bicarbonate level. It is one of the most common acid–base abnormalities in surgical patients. Renal and gastrointestinal losses of potassium and chloride result in hypochloremic, hypokalemic metabolic alkalosis. The infusion of excess bicarbonate can also cause metabolic alkalosis. The administration of loop diuretics may also result in a contraction of extracellular volume and metabolic alkalosis. Hypoventilation may allow for the accumulation of CO₂ and correction of the metabolic alkalosis. The kidneys' response to metabolic alkalosis initially results in alkaline urine as bicarbonate is excreted. With hypochloremic, hypokalemic metabolic alkalosis, the loss of electrolytes and the kidney's mechanism of saving potassium, absorbing bicarbonate instead of chloride, and excreting hydrogen ions will result in paradoxical aciduria.

The clinical problems associated with metabolic alkalosis are manifestations of hypochloremia, hypokalemia, and intravascular volume deficiency. This may be caused by gastrointestinal or renal losses and result in paralytic ileus, cardiac dysrhythmias, and digitalis toxicity.

The treatment of metabolic alkalosis requires replacement of electrolytes (particularly chloride and potassium) and of fluids specific to the type of loss, as well as control of ongoing losses. Once the kidney has adequate intravascular volume, and the electrolytes are replaced, the kidney will again excrete bicarbonate. The treatment is the administration of chloride as a balanced salt solution, for example, NSS. Chloride-unresponsive hypochloremic metabolic alkalosis is characterized by urinary chloride that is >20 mEq/L. This does not usually respond to chloride administration and may require glucocorticoid administration even when the electrolytes are corrected.

SUGGESTED READINGS

- Baggaley A, Ramsay G, Kumar M. Intravenous fluid therapy in the adult surgical patient. *Int J Surg*. 2016;36(1):S46.
- Piper GL, Kaplan LJ. Fluid and electrolyte management for the surgical patient. *Surg Clin North Am*. 2012;92(2):189–205.
- Sweeney RM, McKendry RA, Bedi A. Perioperative intravenous fluid therapy for adults. *Ulster Med J*. 2013;82(3):171–178.
- Voldby AW, Brandstrup B. Fluid therapy in the perioperative setting—a clinical review. *J Intensive Care*. 2016;4:27.

Sample Questions

Questions

Choose the best answer for each question.

1. ADH works to increase intravascular volume by what mechanism?
 - A. By direct vasoconstriction of the renal artery
 - B. By decreasing capillary leak during sepsis
 - C. By increasing water resorption in the distal convoluted tubules and collecting tubules
 - D. By increasing aldosterone secretion
 - E. By vasoconstriction of afferent arterioles in kidney
2. Sodium resorption in exchange for potassium and hydrogen ion secretion in the distal tubules is a direct effect of which of the following?
 - A. ADH
 - B. Aldosterone
 - C. ACTH
 - D. Cortisol
 - E. Testosterone
3. Appropriate maintenance intra venous fluid (IVF) for an 85-kg male who is NPO, but not dehydrated is
 - A. D5 LR at 200 mL/hour.
 - B. D10 NSS at 85 mL/hour.
 - C. LR at 150 mL/hour.
 - D. D5 1/2 NS with 20 mEq KCl/L at 125 mL/hour.
 - E. D5 NSS with 20 mEq KCl/L at 120 mL/hour.
4. Optimal fluid resuscitation for acute fluid loss should always be done with which fluid?
 - A. Any colloid solution
 - B. Iso-osmotic crystalloid solutions that most closely match the source of loss
 - C. LR
 - D. Dextrose-containing fluids
 - E. Hypertonic saline (3%)
5. In sepsis, increased fluid requirements are due to which of the following consequences?
 - A. Vasoconstriction
 - B. Increased ADH secretion
 - C. Decreased capillary permeability
 - D. Arteriole vasodilation and increased capillary permeability
 - E. Aldosterone increase

Answers and Explanations

1. Answer: C

ADH is released from the posterior pituitary gland. The production and release of ADH depends on the activity of intracranial osmoreceptors and volume receptors in the heart. ADH increases the reabsorption of water from cells in distal convoluted tubules and collecting tubules. For more information on this topic, please see the section on Sodium.

2. Answer: B

Normal kidneys excrete sodium when intake is high to maintain homeostasis. Sodium resorption in exchange for potassium and hydrogen ion secretion in the distal tubules is a direct effect of the adrenal cortical hormone aldosterone. This action helps maintain both extracellular volume and osmolarity. Extracellular volume reduction causes renin release by the juxtaglomerular apparatus. Renin cleaves angiotensinogen to produce angiotensin I, which is then converted by ACE to angiotensin II, a potent stimulator of aldosterone secretion. For more information on this topic, please see the section on Sodium.

3. Answer: D

Fluid and electrolyte balance is maintained by the intake of adequate amounts of water, sodium, potassium, and chloride to balance daily obligatory losses. Intake is calculated to balance outputs of urine, stool water, sweat, and combined insensible losses from the lungs and skin. This is called *maintenance fluid*. Given the average normal daily fluid and electrolyte losses, this makes D5 1/2 NS with 20 mEq KCl an ideal maintenance fluid. A guideline frequently cited in the literature for estimating normal daily fluid requirements is the 4:2:1 rule, which states that for normal maintenance fluids per hour, 4 mL are given for the first 10 kg, 2 mL for the second 10 kg, and 1 mL for the remainder of the weight (see Table 2-1). For more information on this topic, please see the section on Fluids and Electrolytes in the Perioperative Period.

4. Answer: B

In the immediate postoperative period, the fluid, electrolyte, and acid–base needs of the patient are related to the need for ongoing resuscitation (iso-osmolar fluids), replacement (loss-specific fluids), and maintenance (daily losses). The fluid needs of the postoperative patient depend on the type and acuity of the procedure. Table 2-2 lists the relative composition of bodily fluids and can be used as a guide for what fluid to use for replacing losses. For more information on this topic, please see the section on Fluids and Electrolytes in the Perioperative Period.

5. Answer: D

Isotonic vascular volume depletion caused by fluid sequestered into interstitial space—as seen in sepsis or locally such as with peritonitis (bacterial or chemical), intestinal obstruction, extensive soft tissue inflammation or trauma—is common. “Third spacing” is sometimes used to refer to this sequestration. Sepsis further decreases intravascular volume by causing vasodilation of arterioles. For more information

on this topic, please see the section on Fluids and Electrolytes in the Perioperative Period.

Surgical Nutrition

Gail A. M. Cresci, Jay M. MacGregor, and Sean Patrick Harbison

This chapter reviews the impact of surgical stress on nutritional status; discusses energy and macro- and micronutrient needs as well as methods to deliver nutrition; and describes postoperative nutritional concerns to achieve the best possible outcomes.

OVERVIEW OF METABOLISM

Impact of Starvation and Stress

During the first 24 to 72 hours of nonstressed starvation, basal energy requirements are reduced and are supplied by liver and muscle glycogen stores. With persistent starvation and glycogen depletion, deamination of gluconeogenic amino acids, such as alanine and glutamine, accounts for an increasingly greater percent of total glucose production to meet preferential needs for glucose by the brain, central nervous system (CNS), and red blood cells. Because of body protein structural and functional importance, they are not a long-term source of fuel, and protein depletion in excess of 20% is not compatible with life. With persistent starvation, fat mobilization, possibly resulting from decreased insulin levels, inhibits lipase and allows for intracellular hydrolysis of triglycerides, which decreases proteolysis and hepatic gluconeogenesis. Because of only partial hepatic oxidation of fatty acids, serum levels of acetoacetate, β -hydroxybutyrate, and acetone increase and can be oxidized to CO_2 and H_2O by tissues such as kidney, muscle, and brain. Although the brain and CNS can convert to utilizing ketoacids for fuel during nonstressed starvation, these by-products of incomplete fatty acid metabolism eventually become toxic. During unstressed starvation, energy expenditure is decreased and a change in the insulin:glucagon ratio to favor mobilization of stored fuels, glycogen and adipose tissue and to minimize lean body tissue loss occurs.

The metabolic response to injury or infection is classically divided into the ebb and flow phase. The ebb phase begins immediately after injury and typically lasts between 12 and 24 hours, but it may last longer depending on injury severity and adequate resuscitation. This early phase is characterized by tissue hypoperfusion and hypometabolism. In order to compensate, catecholamines are released, with norepinephrine being the primary mediator. Released from peripheral nerves, norepinephrine binds to $\beta\beta_1$ receptors in the heart and to α and $\beta\beta_2$ receptors in peripheral and splanchnic vascular beds. This results in increased cardiac contractility and heart rate and vasoconstriction in an attempt to restore blood pressure, increase cardiac performance, and maximize venous return.

The flow phase encompasses the catabolic and anabolic phases and is signaled by high cardiac output with the restoration of oxygen delivery and metabolic substrate. Although the duration of the flow phase depends on the severity of injury and illness, it typically peaks at 3 to 5 days and subsides by 7 to 10 days, merging with the anabolic phase over the next few weeks. During this hypermetabolic phase, although insulin levels are elevated, high levels of catecholamines, glucagon, and cortisol counteract most of insulin's metabolic effects. This hormonal imbalance results in the mobilization of amino acids and free fatty acids from peripheral muscles and adipose tissue. Some of these released substrates are used for energy production, as previously described. Other substrates contribute to the synthesis of proteins in the liver, where humoral mediators increase the production of acute-phase reactants, and in the immune system for healing damaged tissues. The net result is a significant loss of protein, characterized by negative nitrogen balance and decreased adipose stores, accompanied by enlarged extracellular water compartments.

Stress hyperglycemia is common and results from accelerated gluconeogenesis and relative insulin resistance. This can become quite exaggerated in patients with or without underlying diabetes. Glucose control (e.g., blood glucose 80 to 150 mg/dL) is important in surgical patients to limit infectious complications, other morbidities, and mortality.

Determining Energy Requirements

Indirect calorimetry is the measurement of respiratory gas exchange in order to make inference about cellular gas exchange, which equates to metabolic rate and substrate utilization. The measured parameters of indirect calorimetry are oxygen consumption (VO_2) and carbon dioxide production (VCO_2). From these measurements, respiratory quotient and metabolic rate can be calculated. Indirect calorimetry is valid only when respiratory and cellular gas exchange is equivalent. Because of several limitations in using indirect calorimetry, including availability and cost, predictive equations or simplistic weight-based formulas (20 to 30 kcal/kg/day) are used to estimate resting metabolic rate (RMR).

Various conditions (e.g., trauma, burns, pregnancy, lactation) can increase basal metabolic rate (BMR) by 10% to 100%, so many predictive equations add factors for activity and/or injury above BMR. An estimated dry and lean body mass weight is to be used to avoid overfeeding.

In obese people, lean body and cell mass are very difficult to assess, making RMR difficult to predict. With obesity, achieving some degree of weight loss may increase insulin sensitivity, improve nursing care, and reduce the risk of comorbidities. To promote steady weight loss in this population and adequate healing, providing 65% to 70% of energy requirements as measured by indirect calorimetry or 11 to 14 kcal/kg actual body weight is recommended. Protein should be provided at a dose of 2.0 to 2.5 g/kg ideal body weight per day to approximate protein requirements and neutral nitrogen balance.

Macronutrient Requirements

Carbohydrate

Carbohydrates supply 4 kcal of energy/g and glycogen is the principal storage form of glucose. The brain and red and white blood cells are primarily obligate glucose tissues; therefore, approximately 120 g/day is necessary to maintain CNS function. Liver glycogen stores are limited (180 g in a 70-kg person) and are usually

exhausted within 24 hours in the unfed state. The maximal glucose oxidation rate is 4 to 7 mg/kg/minute, roughly equivalent to 400 to 700 g/day in a 70-kg person. During hypermetabolism, oxidized glucose derived from amino acid substrates via gluconeogenesis can yield up to 2 to 3 mg/kg/minute of glucose. Exogenous insulin delivery can increase cellular glucose uptake in critically ill patients; however, it is relatively ineffective in improving glucose oxidation. In order to limit the diabetogenic response, carbohydrates should comprise approximately 50% to 60% of total energy requirements, delivered at 3 to 4 mg/kg/minute. Supplemental insulin can then be used to maintain normoglycemia.

Protein

Proteins provide 4.0 kcal/g and should account for 20% to 30% of the total daily caloric intake or 1.5 to 2 g/kg/day. In the nonstressed state, approximately 2.5% of total body protein is broken down and resynthesized every 24 hours. All protein in the body is functional and should not be considered as a storage form of energy; therefore, any protein utilized for gluconeogenesis and acute-phase protein synthesis should be considered a loss of functional protein. Table 3-1 includes individual serum proteins and their half-life, normal range, and function.

TABLE 3-1 Select Serum Proteins: Classification and Functions

Serum Protein	Function	Half-life	Normal Range	Interpreting Results
Positive				
C-Reactive protein	General marker of inflammation and infection	5 hr	0.2–8 mg/dL	Synthesized by liver Rises during inflammation and infection Falls when infection or inflammation resolves
Negative				
Albumin	Maintains plasma oncotic pressure; carrier for amino acids, zinc, magnesium, calcium, free fatty acids, drugs	21 d	3.5–5.0 mg/dL	Routinely available Synthesized in liver; altered by liver disease Alterations occur in kidney disease with glomerular damage Elevated in dehydration Levels fall with protein-losing enteropathy; may be low in chronic, long-term unstressed malnutrition Negative acute-phase reactant, levels drop in inflammation, shock
Prealbumin (transferrin)	Thyroxine transport, formation of complex with retinol-binding protein	2–3 d	18–38 mg/dL	Synthesized in the liver Highly sensitive to dietary deprivation and refeeding Elevated in renal dysfunction Negative acute-phase reactant
Transferrin	Iron-binding protein	8 d	202–336 mg/dL	Decreased levels when diet deficient in protein Synthesized in liver; altered by liver disease Elevated in iron deficiency, pregnancy, chronic blood loss

				Low levels in chronic diseases, cirrhosis, nephritic syndrome, protein-losing enteropathy Negative acute-phase reactant
Retinol-binding protein	Transports vitamin A; bound to prealbumin	12 hr	2–6 mg/dL	Highly sensitive to acute changes in protein malnutrition and dietary intake Elevated in renal failure Decreased in vitamin A deficiency Negative acute-phase reactant

Glutamine, the most abundant amino acid and primary fuel source for small intestine enterocytes, comprises more than 50% of the free amino acid pool and is synthesized in most tissues of the body. During catabolic illness, glutamine uptake by the small intestine and immunologically active cells can exceed glutamine synthesis and release from the skeletal muscle, making glutamine a conditionally essential amino acid. Although glutamine is a major contributor to homeostasis in the surgical population, improved outcome benefit with exogenous glutamine provision is lacking.

Arginine is a nonessential amino acid in unstressed conditions because of adequate arginine synthesis for normal maintenance of tissue metabolism, growth, and repair. Growth hormone, glucagon, prolactin, and insulin release are all increased with supplemental arginine. Arginine is also the substrate for nitric oxide synthase, producing nitric oxide and citrulline. Nitric oxide is a ubiquitous molecule with significant roles in the maintenance of vascular tone, coagulation cascade, immunity, and gastrointestinal (GI) tract function. Although positive effects on wound healing are noted with arginine supplementation, arginine is controversial and not recommended in severe sepsis, because it is believed to contribute to hemodynamic instability via its conversion to nitric oxide.

Pediatric amino acid solutions have altered amino acid profiles compared with the adult solutions. This is because infants have a number of immature enzymatic metabolic pathways, so that certain amino acids that are considered nonessential for adults are considered essential for infants.

Lipids

Lipids supply on average 9.0 kcal/g and generally should account for 10% to 30% of the total daily caloric load with a minimum of 2% to 4% as essential fatty acids to prevent deficiency. Lipids are the main component in cellular and subcellular membranes. Linoleic and linolenic acids are essential fatty acids that serve as precursors for prostaglandin synthesis and are essential for cell signaling. Essential fatty acids are required for sterol-based hormone production including cortisol, glucocorticoid hormones, and growth hormone, which are important in wound healing and in the response to surgical stress.

Patients supported with parenteral nutrition (PN) should be monitored for tolerance of lipid delivery because long-chain triglyceride solutions may diminish immune function and cause hypertriglyceridemia. Complications may be minimized by infusing lipids continuously over 18 to 24 hours at a rate not to exceed 0.1 g/kg/hour. Most patients tolerate lipid infusions when provided as an intermittent or continuous infusion. Standard intravenous (IV) lipids in the United States contain omega-6 fatty acid–rich soybean oil, which can lead to the generation and accumulation of linoleic and arachidonic acids that can exert proinflammatory effects. A newer formulation contains 30% soybean and medium-chain triglyceride (MCT) oil, 25% olive oil and 15% fish oil, with the addition of alpha-tocopherol, and provides essential fatty acids including

eicosapentaenoic acid (EPA) and docosahexaenoic acid (DHA), MCT, and a decreased omega-6:omega-3 fatty acid ratio. The use of SMOF lipid compared with soybean oil-based lipids reveals improvements in inflammatory markers, liver function, lipid profile, safety, tolerance, and clinical outcomes. It is acceptable not to give lipids during the first week of PN. Once initiated, lipids can be given three times weekly to daily, depending on nutritional needs. They may be combined with the other PN nutrients in solution as part of a total nutrient admixture or given as a separate infusion.

Because of the anti-inflammatory profile of omega-3 fatty acids, they have been provided to critically ill patients as well as patients with chronic inflammatory processes. Omega-3 fatty acids EPA and DHA displace omega-6 fatty acids from the membranes of immune cells, thus reducing systemic inflammation through the production of biologically less inflammatory prostaglandins (prostaglandin E₃) and leukotrienes of the 5-series. EPA and DHA (fish oils) have also been shown to reduce neutrophil attachment and transepithelial migration to modulate systemic and local inflammation, and they also help stabilize the myocardium and lower the incidence of cardiac arrhythmias. The use of enteral formulations containing omega-3 fatty acids and arginine is recommended perioperatively for enhanced postoperative recovery.

Other Requirements

Fluid and Electrolytes

The goals of fluid management are discussed in Chapter 2. Because fluid requirements can fluctuate in the critically ill, maximally concentrating the nutritional regimen and providing it separately from other fluids is advised. Upon patient stabilization, fluid, electrolyte, and nutrient requirements can be combined. Typical adult maintenance electrolyte needs are shown in Table 3-2. A careful daily monitoring of losses and serum concentrations should be done to guide supplemental replacement as needed.

TABLE 3-2 General Daily Parenteral Electrolyte and Mineral Recommendations

	Adults	Infants and Children
Sodium	50–250 mEq	2–4 mEq/kg
Potassium	30–200 mEq	2–3 mEq/kg
Chloride	50–250 mEq	2–3 mEq/kg
Phosphate	10–40 mmol	0.5–2 mmol/kg
Calcium	10–20 mEq	1–3 mEq/kg
Magnesium	10–30 mEq	0.25–0.5 mEq/kg

Vitamins and Minerals

Vitamins and minerals are essential for optimal postoperative recovery. The antioxidant vitamin C is required for collagen, carnitine, and neurotransmitter synthesis and for the immune-mediated and antibacterial functions of white blood cells. Iron is essential for producing hemoglobin and myoglobin, which are necessary for muscle iron storage, and cytochromes, which are necessary for the oxidative production of cellular energy. Vitamin K is required for blood clotting. Trace element deficiencies of zinc, copper, manganese, and selenium

can lead to impaired wound healing, glucose metabolism, and protein sulfination. Supplemental vitamin A may assist wound healing in surgical patients requiring steroid medications by aiding in collagen cross-linking.

ASSESSMENT OF NUTRITIONAL STATUS

Increased postoperative morbidity and mortality are associated with preoperative malnutrition. It is estimated that approximately 30% to 50% of hospitalized patients are malnourished. Therefore, nutritional screening, assessment, and intervention are necessary components of patient evaluation.

Nutrition Risk Screening and Impact on Surgical Complications

A thorough history and physical examination remains a primary nutritional assessment tool. Surgical patients should be screened for risk factors including comorbidities, magnitude of the proposed surgical procedure, medications, body mass index (BMI), recent unexplained weight changes, cachexia, and unplanned changes in diet or appetite.

An accurate height and dry body weight is to be used for nutritional calculations. A nutrition-focused history and physical exam, including muscle and fat losses, can reveal the signs and symptoms of nutrient and vitamin deficiencies or toxicities (Table 3-3), and patients should be screened for nutrition risk within 24 hours of admission with referral to a dietitian for full nutrition assessment. Many medications have nutritionally related side effects or increase nutrient requirements. Recent unexplained lean body mass weight loss of 10% over 2 to 6 months or 5% in 1 month and a BMI >30 or <18 are associated with increased postoperative complications. Although visceral proteins are not markers of nutritional status, albumin and total protein levels may reflect long-term nutritional adequacy in a nonstressed state and may be an additional marker for preoperative nutritional risk in nonhypermetabolic general surgical patients. These levels can be affected by fluid shifts and are thus not useful in the acute care setting. Serum prealbumin levels may be evaluated along with acute-phase proteins (e.g., C-reactive protein [CRP]) to assist in the delineation of an inflammatory process, but are not reflective of nutritional status (see below for further detail).

TABLE 3-3 Nutrient Deficiencies Revealed by Physical Examination

Suspected Nutrient Deficiency	Physical Findings
General	
Protein, calories	Loss of weight, muscle mass, or fat stores; growth retardation; poor wound healing; infections
Protein, thiamin	Edema (ankles and feet; rule out sodium and water retention, pregnancy, protein-losing enteropathy)
Obesity	Excessive adipose tissue
Iron	Anemia, fatigue
Skin	
Protein, vitamin C, zinc	Poor wound healing, pressure ulcers; cellophane appearance
Protein, thiamin	Body edema; round swollen face (moon face)
Essential fatty acids, vitamin A,	Xerosis (rule out environmental cause, lack of hygiene, aging, uremia, hypothyroidism);

pyridoxine	follicular hyperkeratosis; mosaic dermatitis (plaques of skin in center, peeling at periphery on shins)
Vitamin C	Slow wound healing; petechiae (especially perifollicular)
Niacin	Pigmentation; desquamation of sun-exposed areas
Zinc	Delayed wound healing; acneiform rash; skin lesions; hair loss
Vitamin K or Vitamin C	Excessive bleeding, petechiae, ecchymoses; small red, purple, or black hemorrhagic spots
Iron	Pallor; fatigue
Dehydration (fluid)	Poor skin turgor
Excess β carotene	Yellow pigmentation of palms of hands with normal white sclera
Eyes	
Iron, folate, or vitamin B ₁₂	Pale conjunctivae (anemia)
Vitamin A	Bitot's spots, conjunctival xerosis, corneal xerosis, keratomalacia
Riboflavin, pyridoxine, niacin	Redness, fissuring in corners of eyes
Thiamin, phosphorus	Ophthalmoplegia
Hyperlipidemia	Corneal arcus, xanthelasma
Hair	
Protein	Hair lacks shine, luster; flag sign; easily plucked with no pain
Vitamin C, copper	Corkscrew hair; unemerged, coiled hairs
Protein, biotin, zinc	Sparse
Nose	
Riboflavin, niacin, pyridoxine	Seborrhea on nasolabial area, nose bridge, eyebrows, and back of ears (rule out poor hygiene)
Nails	
Iron	Koilonychia (considered normal if seen on toenails only)
Protein	Dull, lusterless with transverse ridging across nail plate
Vitamins A and C	Pale, poor blanching, irregular, mottled
Protein, calories	Bruising, bleeding
Vitamin C	Splinter hemorrhages
Lips and Mouth	
Niacin, riboflavin, pyridoxine	Cheilosis, angular scars
Riboflavin, pyridoxine, niacin, iron	Angular stomatitis
Tongue	
Riboflavin, niacin, folate, iron	Atrophic filiform papillae
Vitamin B ₁₂	Glossitis
Zinc	Taste atrophy
Riboflavin	Magenta tongue

Teeth	
Excess sugar, vitamin C	Edentia, caries
Fluorosis	Mottled tooth enamel
Gums	
Vitamin C	Swollen, bleeding gums; receding gums
Neck	
Iodine	Enlarged thyroid gland
Protein, bulimia	Enlarged parotid glands (bilateral)
Excess fluid	Venous distention, pulsations
Thorax	
Protein, calories	Reduced muscle mass and strength, shortness of breath, fatigue, reduced pulmonary function
Cardiac system	
Thiamin	Heart failure
Gastrointestinal system	
Protein, calories, zinc, vitamin C	Poor wound healing
Protein	Hepatomegaly
Urinary tract	
Dehydration	Dark, concentrated urine
Overhydration	Light-colored, diluted urine
Musculoskeletal system	
Vitamin D, calcium	Rickets, osteomalacia
Vitamin D	Persistently open anterior fontanel (after age 18), craniotables (softening of skull across back and sides before age 1); epiphyseal enlargement (painless) at wrist, knees, and ankles; pigeon chest and Harrison sulcus (horizontal depression on lower chest border)
Protein	Emaciation, muscle wasting, swelling, pain, pale hair patches
Vitamin C	Swollen, painful joints
Thiamin	Pain in thighs, calves
Nervous system	
Protein	Psychomotor changes (listless, apathetic); mental confusion
Vitamin B ₁₂ , thiamin, vitamin B ₆	Weakness, confusion, depressed reflexes, paresthesias, sensory loss, calf tenderness
Niacin, vitamin B ₁₂	Dementia
Calcium, vitamin D, magnesium	Tetany

Every surgical procedure carries some risk of postoperative complications, and this risk correlates linearly with the magnitude and complexity of individual procedures, as well as preoperative nutrition levels. There is a linear increase in complications in patients undergoing elective GI surgery, because preoperative albumin

decreases from normal to levels below 2.0 g/dL. Patients undergoing esophagectomy appear at risk if albumin drops below 3.75 g/dL. Complications increase in patients undergoing gastrectomy or pancreatic surgery when preoperative albumin levels drop below 3.25 g/dL. Patients undergoing elective colectomy have little increased risk unless preoperative albumin levels drop below 2.5 g/dL.

OPTIONS FOR NUTRITIONAL THERAPY

Patients unable to self-consume adequate nutrients orally (at least 80% of nutritional needs) require adjunctive nutritional therapy in the form of either enteral nutrition (EN) or PN.

Enteral Nutrition

Table 3-4 lists commonly used feeding tube access techniques for short-term and long-term enteral nutritional support. Critically ill patients best tolerate continuous infusion, with bolus or intermittent infusion reserved for stable patients requiring long-term enteral feeding and gastric infusion.

TABLE 3-4 Methods for Gaining Enteral Feeding Access	
Short-Term Access (<4 wk)	Long-Term Access (>4 wk)
Naso/oroenteric access	Percutaneous feeding tube
Spontaneous passage	PEG
Active passage	PEG/J
Bedside, assisted	DPEJ
Endoscopic	Laparoscopic
Fluoroscopic	Gastrostomy
Operative (passed in operating room)	Jejunostomy
	Surgical
	Gastrostomy
	Jejunostomy

DPEJ, direct percutaneous endoscopic jejunostomy; PEG, percutaneous endoscopic gastrostomy; PEG/J, percutaneous endoscopic transgastric jejunostomy.

The GI tract is the body's largest immunologic organ serving as a protective barrier against intraluminal toxins and bacteria. The body's immunoglobulin-producing cells line the GI tract, with 80% of the body's synthesized immunoglobulin being secreted here. Trillions of microbes inhabit the GI tract and are important for immune and barrier protection in addition to digestion, synthesis of vitamins and enzymes.

Current nutrition guidelines recommend that EN be started within the first 24 to 48 hours of intensive care unit (ICU) and hospital admission because there is a "window of opportunity" that exists following a hypermetabolic insult. Early feedings are associated with less gut permeability and diminished activation and release of inflammatory cytokines. The impact of early EN on patient outcome appears to be a dose-dependent effect. Low rate feeding, often termed "trophic" feeds (10 to 30 mL/hour), may be sufficient to

prevent mucosal atrophy but is insufficient to achieve the usual endpoints desired from EN therapy. All efforts should be made to achieve goal EN feedings in hemodynamically stable patients, but if this is not feasible, initiation of PN should be considered to prevent excessive energy and protein deficits. The majority of patients can tolerate a standard enteral formula. Initiation of immune-modulated formulas perioperatively in GI surgery and trauma patients may help reduce infections and infectious complications.

Parenteral Nutrition

PN is an IV infusion of a hyperosmolar solution that contains macronutrients (dextrose, protein, lipids), micronutrients, electrolytes, and fluids. PN is given via a central venous catheter in order to accommodate its osmolarity. Table 3-5 lists PN indications.

TABLE 3-5 Indications and Contraindications for PN Therapy

Indications	Consensus
Nonfunctional GI tract	Obstruction, ileus Distal to site of possible enteral access Malnutrition awaiting surgery and needed for ≥ 7 d Prolonged ileus (≥ 7 d) with poor nutritional status Intractable vomiting or diarrhea For losses >500 – $1,000$ mL/d Unable to maintain adequate nutritional status Short bowel syndrome Inability to absorb adequate nutrients enterally <60 cm small bowel may require indefinite provision
Inability to adequately utilize GI tract	Slow progression of enteral feeding Unable to provide at least 60% nutrient needs enterally for ≥ 7 d Enterocutaneous fistula Fistula exhibits increased output with enteral feeding High-output fistula (>200 mL/d) Unable to safely gain enteral access Patient at nutritional risk Anticipated duration of need ≥ 7 d
Perioperative support	Preoperative Severely malnourished and EN not feasible Provide for at least 5–7 d preoperatively Postoperative If severely malnourished and initiated preoperative, begin as soon as resuscitated Provide if therapy anticipated to be for ≥ 7 d
Critical care	Unable to gain enteral access Resuscitated and hemodynamically stable Expected to remain NPO ≥ 7 d
Severe pancreatitis	If enteral feeding worsens condition

Provide if anticipate therapy to be for ≥ 7 d	
Contraindications	
No central venous access	Safe access not achievable
EN as alternative therapy	All means of providing EN not attempted
Well nourished, short duration	No indication of nutrition risk Anticipated need ≤ 7 d
Postoperative provision only	If not provided preoperatively Provide postoperatively only after 7 d of EN not being feasible
Grim prognosis when PN will be of no benefit	End-of-life issues preclude nutritional support

EN, enteral nutrition; GI, gastrointestinal; NPO, Nil per os; PN, parenteral nutrition.

PN increases the likelihood of hyperglycemia, even in nondiabetic patients. PN should not be initiated if blood glucose levels are ≥ 300 mg/dL; blood glucose should be treated to achieve an acceptable range (80 to 150 mg/dL) prior to initiating PN. Dextrose can be initiated at 150 to 250 g/day depending on the patient's expected glucose tolerance and/or tolerance to prior dextrose infusions (e.g., IV dextrose). If after 24 hours glycemic control is acceptable, then the dextrose can be advanced to goal over the next 24 to 48 hours as tolerated. Protein can be provided at the targeted patient goal but may need to be adjusted for patients with acute renal or liver failure. Lipids may be infused 3 to 4 times weekly or daily and for up to 24 hours, depending upon a patient's nutritional needs. Prolonged lipid-based sedation needs to be considered in energy provision.

Peripheral Parenteral Nutrition

Peripheral parenteral nutrition (PPN) is generally not recommended, but if provided should be for only short periods (≤ 2 weeks) because it provides insufficient nutrients (800 to 1,200 kcal/day). Generally, decisions to use PPN are based on energy demands, anticipated duration of use, and availability of peripheral IV access and tolerance to large fluid volumes.

Parenteral Nutrition: Advantages and Disadvantages

The advantages of PN are the following: a functional GI tract is not required; nutrients are delivered easily; and it provides an enhanced provision of nutritional requirements. The disadvantages are the following: increased systemic hyperglycemia and hyperinsulinemia; increased metabolic complications; increased infectious complications and morbidity; and increased liver complications (e.g., biliary stasis, cholecystitis, liver fibrosis), bacteremia, and gut mucosal atrophy. Table 3-6 lists the metabolic complications of PN.

TABLE 3-6 Metabolic Complications of PN

Complication	Possible Cause	Treatment
Hypovolemia	Inadequate fluid provision, over diuresis	Increase free-water delivery
Hypervolemia	Excess fluid delivery, renal dysfunction, congestive heart failure, hepatic failure	Fluid restriction, diuretics, dialysis

Hypokalemia	Refeeding syndrome, inadequate potassium provision, increased losses	Increase IV potassium
Hyperkalemia	Renal dysfunction, too much potassium provision, metabolic acidosis, potassium-sparing drugs	Decrease potassium intake, potassium binders, dialysis in extreme cases
Hyponatremia	Excessive fluid provision, nephritis, adrenal insufficiency, dilutional states	Restrict fluid intake, increase sodium intake as indicated clinically
Hypernatremia	Inadequate free-water provision, excessive sodium intake, excessive water losses	Decrease sodium intake, replete free-water deficit
Hypoglycemia	Abrupt discontinuation of PN, insulin overdose	Dextrose delivery
Hyperglycemia	Rapid infusion of large dextrose load, sepsis, pancreatitis, steroids, diabetes, elderly	Insulin, decrease dextrose as indicated
Hypertriglyceridemia	Inability to clear lipid provision, sepsis, too much exogenous dextrose and insulin provision, multisystem organ failure, medications altering fat absorption, history of hyperlipidemia	Decrease lipid volume provided, increase infusion time, hold lipids up to 14 d to normalize levels
Hypocalcemia	Decreased vitamin D intake, hypoparathyroidism, citrate binding of calcium resulting from excessive blood transfusion, hypoalbuminemia	Calcium supplementation
Hypercalcemia	Renal failure, tumor lysis syndrome, bone cancer, excess vitamin D delivery, prolonged immobilization-stress hyperparathyroidism	Isotonic saline, inorganic phosphate supplementation, corticosteroids, mithramycin
Hypomagnesemia	Refeeding syndrome, alcoholism, diuretic use, increased losses, medications, diabetic ketoacidosis, chemotherapy	Magnesium supplementation
Hypermagnesemia	Excessive magnesium provision, renal insufficiency	Reduce magnesium provision
Hypophosphatemia	Refeeding syndrome, alcoholism, phosphate-binding antacids, dextrose infusion, overfeeding, secondary hyperparathyroidism, insulin therapy	Phosphate supplementation, discontinue phosphate-binding antacids, avoid overfeeding, initiate dextrose delivery cautiously
Hyperphosphatemia	Renal dysfunction, excessive provision	Reduce phosphate delivery, phosphate binders
Prerenal azotemia	Dehydration, excessive protein provision, inadequate nonprotein calorie provision with mobilization of endogenous proteins	Increase fluid intake, reduce protein delivery, increase nonprotein calories
Essential fatty acid deficiency	Inadequate polyunsaturated long-chain fatty acid provision	Provide lipids

IV, intravenous; PN, parenteral nutrition.

Enteral Nutrition: Advantages and Disadvantages

The advantages of EN are as follows: attenuation of the metabolic response to stress, improved nitrogen balance, better glycemic control, increased visceral protein synthesis, increased GI anastomotic strength and increased collagen deposition, stimulation of the gut-associated lymphoid tissue, reduced nosocomial infections, enhanced visceral blood flow, increased variety of nutrients for delivery, and reduced risk of GI bleeding. Although a few studies have shown a differential effect on mortality, EN has consistently resulted in better outcomes generally by reducing infectious morbidity (pneumonia and central-line infections) in most

patient populations and specifically by reducing abdominal abscess in trauma patients. The disadvantages of EN are the inability to consistently provide adequate nutrition via the GI tract, difficulties obtaining GI feeding access, and increased intolerance to enteral feedings. The complications of EN are jejunal necrosis, aspiration, diarrhea, and respiratory compromise. In addition, the formulas themselves can induce problems related to their composition (Table 3-7).

TABLE 3-7 Common Complications Associated with Enteral Feeding

Complication	Possible Causes	Corrective Measures
Mechanical		
Obstructed feeding tube	Crushed medications administered through tube	Give medications as elixir
	Formula coagulated in tube because of contact with acidic medium (gastric contents, medications)	Flush tube with water before and after each medication
	Formula viscosity excessive for feeding tube	Use less viscous formula and a pump
	Formula buildup inside tube	Flush tube with water under pressure several times per day
Metabolic		
Hyperglycemia	Metabolic stress, sepsis, trauma, diabetes mellitus	Treat origin of stress and provide insulin needed to maintain blood glucose of 110–150 mg/dL Avoid excessive carbohydrate delivery
Altered serum electrolytes	Inadequate electrolytes in formula	Change formula
	Refeeding syndrome	Monitor electrolytes closely (K^+ , Mg^{2+} , PO_4) and replace as indicated
Dehydration	Osmotic diarrhea caused by rapid infusion of hyperosmolar formula	Avoid hyperosmolar formulas delivered into the small intestine
	Excessive protein, electrolytes, or both	Increase fluid provision or reduce protein and electrolytes
	Inadequate free-water provision	Ensure adequate free-water provision
Overhydration	Excessive fluid intake	Assess fluid intake; monitor daily fluid intake and output
	Rapid refeeding in malnourished patient	Use calorically dense formula to reduce free-water provision
	Cardiac, hepatic, or renal insufficiency	Diuretic therapy
	Increased extracellular mass catabolism causing loss of body cell mass with subsequent potassium loss	Monitor serum electrolytes, body weight daily; weight change >0.2 kg/d reflects decrease or increase of extracellular fluid
Gradual weight loss	Inadequate calories	Ensure patient is receiving estimated calorie requirements

	Malabsorption	Adjust nutrient delivery as indicated on the basis of patient monitoring Adjust nutrient composition or add PN if there is malabsorption of nutrients
Excessive weight gain	Excess calories	Ensure patient is receiving caloric needs
	Volume overload	Rule out weight gain due to volume status
Visceral protein depletion	Active inflammatory process	Treat cause of inflammation
	Inadequate calories or protein	Adjust calorie and protein provision if inflammatory markers are normal
Essential fatty acid deficiency	Prolonged (>10 d) lack of sufficient lipid provision (LCT)	Include at least 4% of daily caloric needs as essential fatty acids

Gastrointestinal

Nausea and vomiting	Excessive formula volume or rate of infusion	Decrease rate of infusion or volume infused
	Hyperosmolar formula infusion (especially in small intestine)	Change to isotonic formula
	Delayed gastric emptying	Add prokinetic agent Change to lower fat formula
	Improper tube location	Reposition tube if needed
	Very cold formula provided	Provide formula at room temperature
	Smell of enteral formulas	Use polymeric formula as less offensive odor
Diarrhea	Excessive rate of infusion of formula	Decrease infusion rate
	Bolus feedings into small intestine	Only continuous feeds into small bowel
	Hyperosmolar formula infused	Change to isotonic formula
	Hyperosmolar medication infused	Avoid hyperosmolar medications or dilute with water prior to giving
	Altered GI anatomy or short bowel syndrome Malabsorption	Change to hydrolyzed, free amino acid and MCT oil-containing formula
	Lactose intolerance	Use lactose-free formula
	GI bacterial overgrowth	Check stool for pathogens and treat accordingly
	Antibiotic therapy	Consider prebiotics and/or probiotics
Vomiting and diarrhea	Contamination	Check sanitation of formula and equipment and assure proper handling technique
Abdominal distention, bloating, cramping, gas	Rapid bolus or intermittent infusion with cold formula	Administer formula at room temperature
	Rapid infusion with syringe	Infuse continuously and gradually advance to goal
	Nutrient malabsorption or maldigestion	Hydrolyzed formula, MCT containing, lactose free
	Rapid administration of MCT	Administer MCT gradually as tolerated

Constipation	Lack of fiber	Add fiber formula
	Inadequate free water	Assure adequate free water
	Fecal impaction, GI obstruction	Rectal exam, digital disimpaction
	Inadequate physical activity	Increase physical therapy if able to, turn patient
	Medications	Stool softener
Aspiration or gastric retention of formula	Altered gastric motility, diabetic gastroparesis, altered gag reflex, altered mental status	Postpyloric nutrient delivery with continuous infusion
	Gastric, vagotomy surgery	Add prokinetic agent
	Head of bed <30°	Elevate head of bed >30° if possible
	Displaced feeding tube	Verify feeding tube placement and reposition as needed
	Ileus or hemodynamic instability	For prolonged intolerance, may need PN
	Medications that slow gastric emptying (opiates, anticholinergics)	Evaluate medications and change if able to

GI, gastrointestinal; LCT, long-chain triglycerides; MCT, medium-chain triglycerides; PN, parenteral nutrition.

Parenteral Nutrition Therapy Indications

Several organizations have developed practice guidelines to identify appropriate and inappropriate indications for PN (see Table 3-5). PN should be provided only in those patients where enteral nutrient provision is not feasible for 7 or more days. Malnourished surgical patients benefit most if PN is provided for a minimum of 7 to 10 days preoperatively and then continued throughout the perioperative period.

ASSESSMENT OF NUTRITIONAL EFFECTIVENESS

Catabolism to Anabolism Switch

Nutritional support does not convert a septic catabolic patient into an anabolic state. Numerous hormonal and inflammatory factors that limit the effectiveness of exogenously administered nutritional substrates are present. Only the resolution of the underlying stress can reverse these effects. The switch from catabolism to anabolism is one of the signs that the hypermetabolic response of stress is resolving and the patient is improving.

Nitrogen Balance Studies

Nitrogen balance studies reflect the balance between exogenous nitrogen intake and renal removal of nitrogen-containing compounds. Nitrogen balance studies are not protein turnover studies that require labeled (stable isotope) protein methods. Nitrogen balance studies are most accurate in patients who receive a defined and consistent nutrient intake. For these calculations, proteins are assumed to be 16% nitrogen (6.25 g of protein = 1 g of nitrogen). Nitrogen balance is calculated by subtracting the excreted nitrogen (24-hour urine urea nitrogen collection plus insensible losses) from the nitrogen intake provided in the nutrition therapy. A

positive nitrogen balance in the range of 2 to 4 g of nitrogen per day indicates an anabolic state. The validity of nitrogen balance is affected by severe nitrogen retention disorders (e.g., creatinine clearance <50 mL/minute, severe hepatic failure), massive diuresis, abnormal nitrogen losses through excessive diarrhea or large draining wounds or fistulas, skin exfoliation as in burns, and the accuracy of protein and amino acid intake data.

Serum Proteins

During the acute-phase response to injury, a systemic response to stress and inflammation, the liver reprioritizes transport protein synthesis (e.g., albumin, prealbumin), downregulating synthesis and upregulating the synthesis of acute-phase proteins (e.g., CRP). Transport proteins become a marker of severity of illness and inflammation, not malnutrition. Altering the nutritional plan when a prealbumin level is low and a CRP is high will not result in improved nutritional status and may result in complications of overfeeding. However, once the inflammation resolves and CRP levels decrease, then it may be reasonable to alter the nutritional plan if prealbumin levels remain low. In addition, because of the long half-life of serum albumin and its depletion with large fluid volumes, it is not an accurate marker during acute illness, but rather a good prognostic indicator of surgical risk when evaluated in the preoperative, ambulatory care setting.

Other Biochemical Parameters

Other various laboratory assays exist that reflect a change in nutrition status, tolerance, or response to nutrition therapy. Electrolyte and micronutrients should be evaluated when deficiencies or toxicities are suspected. Hepatic, renal, and respiratory function strongly affects a patient's dietary prescription and should be included in the nutrition assessment and monitoring process. Iron levels, iron transport proteins, hemoglobin, and hematocrit with indices may determine an anemia of nutritional origin. Serum magnesium and calcium vary inversely with albumin levels. Correction of total serum levels of these elements should be made for serum albumin levels. Currently, only calcium has an accepted correction value calculated by the formula: $Ca_{(true)} = Ca_{(serum)} + 0.8(Alb_{(normal)} - Alb_{(actual)})$. Measurements of ionized calcium can also be used. In general, total magnesium levels >1.5 mg/dL, even without albumin correction, rarely result in metabolic consequences.

COMPLICATIONS OF INITIATING NUTRITIONAL THERAPY

Refeeding Syndrome

Refeeding syndrome may be defined as a constellation of fluid, micronutrient, electrolyte, and vitamin imbalances that occur within the first hours to days following nutrient infusion in a chronically starved patient. Refeeding syndrome can include hemolytic anemia, respiratory distress, paresthesias, tetany, and cardiac arrhythmias. Typical laboratory findings include hypokalemia, hypophosphatemia, and hypomagnesemia. Reported risk factors for refeeding syndrome include prolonged inadequate nutrient intake, due to nausea or vomiting, as in a patient with an intestinal obstruction, as well as alcoholism, anorexia nervosa, marasmus, rapid refeeding, and excessive dextrose infusion. In these patients, proportional increases in the provision of carbohydrate-dependent electrolytes such as magnesium and phosphorus, protein-

dependent electrolytes such as potassium, and volume-dependent electrolytes such as sodium should be made as the macronutrients are increased. Dextrose should be limited initially to 100 to 150 g/day. In addition, a careful observation and replacement of potassium, magnesium, and phosphorous levels is necessary because they may fall rapidly with refeeding.

Transition from Parenteral to Enteral Nutrition

Before discontinuing PN, assurance that the patient is consuming and absorbing adequate nutrients enterally is imperative. To avoid complications of overfeeding, PN should be sequentially decreased as the enteral intake and tolerance improves. PN may be discontinued once the patient is tolerating approximately 60% to 80% of goal nutrients via the enteral route and may be reduced and discontinued over a 24- to 48-hour period. If PN is inadvertently, but abruptly, discontinued in patients who are not eating, all insulin should be stopped and blood glucose levels should be monitored for 30 to 120 minutes after the discontinuation of PN, with the appropriate therapy for hypoglycemia implemented. Previously, most clinicians advocated the immediate initiation of 10% dextrose in water (D₁₀W) if PN was abruptly discontinued, but most clinicians now find that it is unnecessary and that patient monitoring is adequate. If PN was used as a vehicle for medication or electrolyte administration, an alternate plan should be made once it is discontinued.

NUTRITIONAL CONCERNS FOR PATIENTS UNDERGOING SURGERY

Digestive Tract Surgery

Various surgical interventions involving the GI tract can result in malabsorption and maldigestion that in turn lead to nutritional deficiencies (Tables 3-8 and 3-9). Understanding where nutrients are absorbed in the GI tract will aid in determining which nutrient may become deficient postoperatively (Fig. 3-1). Dumping syndrome is a common complication of upper GI surgery, and therefore, an antidumping diet should be the first intervention to resolve the problem (Table 3-10).

TABLE 3-8 Nutritional Consequences of Gastrointestinal Surgery

Location/Procedure	Potential Consequence
Total gastric and truncal vagotomy	Impairs proximal and distal motor function of the stomach Digestion and emptying of solids are retarded Emptying of liquids is accelerated
Total gastrectomy	Early satiety, nausea, vomiting Weight loss Inadequate bile acids and pancreatic enzymes available because of anastomotic changes Malabsorption Protein-calorie malnutrition Anemia Dumping syndrome Bezoar formation Vitamin B ₁₂ deficiency Metabolic bone disease
Subtotal gastrectomy with	Early satiety

vagotomy	Delayed gastric emptying Rapid emptying of hypertonic fluids
Proximal small intestine	Malabsorption of vitamins (A, D) and minerals (calcium, magnesium, iron)
Gastric bypass	Protein–calorie malnutrition from malabsorption due to dumping, unavailability of bile acids, and pancreatic enzymes due to anastomotic changes Bezoar formation
Distal small intestine	Malabsorption of water-soluble vitamins (folate, vitamins B ₁₂ , B ₁ , B ₂ , C, pyridoxine) and minerals Protein–calorie malnutrition due to dumping Fat malabsorption Bacterial overgrowth if ileocecal valve is resected
Colon	Fluid and electrolyte malabsorption—potassium, sodium, chloride

TABLE 3-9 Nutrient Deficiencies Associated with Gastric Surgery

Deficiency	Causes
Microcytic anemia	Iron malabsorption or deficiency • Total and subtotal gastrectomy • Achlorhydria leads to insufficient ◦ cleavage of iron from food to which it is bound ◦ reduction and solubilization of ferric iron to the ferrous form • Bilroth II is more common as the primary sites of absorption are bypassed • Reduced intake of iron-rich foods due to intolerance and reduced gastric capacity • Supplementation: 325 mg ferrous sulfate twice daily with the coadministration of vitamin C
Macrocytic anemia	Folate, vitamin B₁₂ deficiency, or anemia • Achlorhydria leads to insufficient liberation of vitamin B₁₂ from protein foods it is bound • Reduced intrinsic factor leads to a reduced binding of vitamin B₁₂ • Reduced intake of protein-rich foods due to intolerance and reduced gastric capacity • Intramuscular vitamin B₁₂ monthly injections (1,500 µg)
Metabolic bone disease	Calcium deficiency or malabsorption • Bilroth II is more common than BI procedure because of bypassing of the duodenum and proximal jejunum • Rapid gastric emptying can reduce absorption • Fat malabsorption can lead to insoluble calcium soap formation • Vitamin D malabsorption may accompany fat malabsorption, which can impair calcium and phosphorous metabolism • Daily supplementation: 1,500 mg calcium, 800 IU vitamin D

IU, international units

TABLE 3-10 Postgastrectomy/Antidumping Diet

Principles of Diet
Postoperatively, some discomfort (gas, bloating, cramping) and diarrhea may occur. To reduce the likelihood of these symptoms, a healthy, nutritionally complete diet should be followed. Every person may react to foods differently. Foods should be reintroduced into the diet slowly.
Diet Guidelines

1. Eat small, frequent “meals” per day.
2. Limit fluids to 4 oz (1/2 cup) at a meal. Just enough to “wash” food down.
3. Drink remaining fluids at least 30–40 min before and after meals.
4. Eat slowly and chew foods thoroughly.
5. Avoid extreme temperatures of foods.
6. Use seasonings and spices as tolerated (may want to avoid pepper, hot sauce).
7. Remain upright while eating and at least 30 min after eating.
8. Avoid simple sugars in foods and drinks.
9. Examples: fruit juice, Gatorade, PowerAde, Kool-Aid, sweet tea, sucrose, honey, jelly, corn syrup, cookies, pie, doughnuts.
10. Complex carbohydrates are unlimited.
11. Examples: Bread, pasta, rice, potatoes, vegetables
12. Include a protein-containing food at every meal.
13. Limit fats (<30% of total calories). Avoid fried foods, gravies, fat-containing sauces, mayonnaise, fatty meats (sausage, hot dogs, ribs), chips, biscuits, pancakes.
14. Milk and dairy products may not be tolerated because of lactose. Introduce these slowly into the diet if they were tolerated preoperatively. Lactose-free milk or soy milk is suggested.

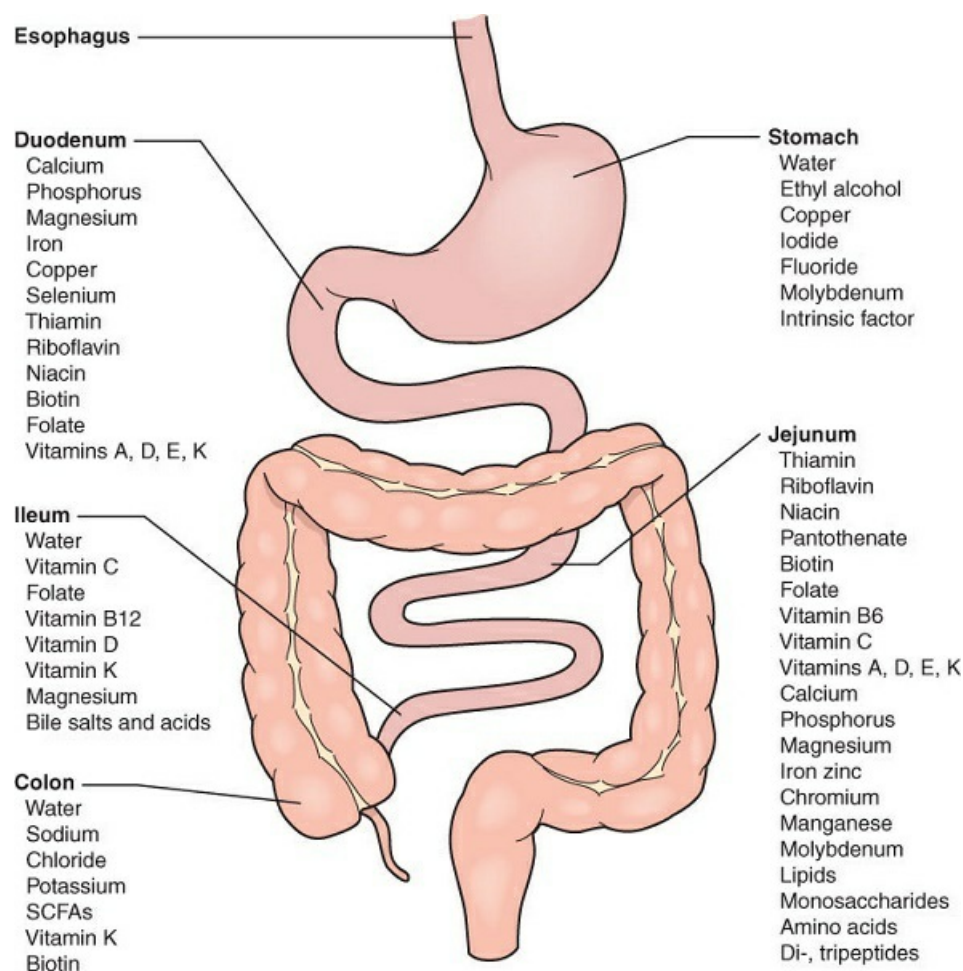

Figure 3-1 Nutrient absorption in the gastrointestinal tract. SCFA, short-chain fatty acids.

Optimization of nutritional status and intervention is a component of enhanced recovery after surgery (ERAS) protocols. ERAS protocols are multimodal and address preoperative nutrition optimization, early postoperative diet delivery with regular foods and nutritional supplements, and gum chewing to reduce incidence of postoperative ileus, expedite hospital discharge, and minimize postoperative complications.

LOOKING AHEAD

Nutritional assessment and support of surgical patients impacts surgical outcome. With increased pressure to reduce hospital stay and complications and prevent readmissions, the nutritional status of patients is closely scrutinized by regulatory agencies, our hospitals, and payers. The role of PN in the achievement of full nutritional support is undergoing renewed interest and investigation, as is tailored enteral nutritional support. Prevention of complications will likely become even more important, emphasizing the role and benefit of preoperative nutritional supplementation when possible.

SUGGESTED READINGS

Evans DC, Martindale RG, Kiraly LN, et al. Nutrition optimization prior to surgery. *NutrClinPract*. 2014;29:10–21.

Martindale RG, McClave SA, Taylor B, et al. Perioperative nutrition: what is the current landscape? *JPEN J Parenter Enteral Nutr*. 2013;37(5 suppl):5S–20S.

McClave S, Taylor BE, Martindale RG, et al. Guidelines for the provision and assessment of nutrition support therapy in the adult critically ill patient: Society of Critical Care Medicine (SCCM) and American Society for Parenteral and Enteral Nutrition (A.S.P.E.N.). *JPEN J Parenter Enteral Nutr*. 2016;40:159–211.

Wischmeyer PE. Tailoring nutrition therapy to illness and recovery. *Critical Care*. 2017;21(suppl 3):316.

Sample Questions

Questions

Choose the best answer for each question.

1. A 27-year-old man is in the ICU 24 hours after an automobile collision. He has a left pneumothorax, multiple broken ribs, a ruptured spleen requiring splenectomy, a pelvic fracture, and bilateral femur fractures. He is intubated and is now hemodynamically stable. Which of the following reflects current nutrition guidelines?
 - A. Nil per os for at least 72 hours
 - B. Trophic feeds (10 to 30 mL/hour) within 24 to 48 hours.
 - C. EN within 24 to 48 hours
 - D. Total PN within 24 to 48 hours
 - E. Total PN with trophic feed (10 to 30 mL/hour) within 24 to 48 hours
2. A 45-year-old man was admitted to the hospital 3 days ago with nausea and vomiting due to a gastric outlet obstruction. Further studies have confirmed a gastric cancer involving the antrum of the stomach. He has a history of alcohol abuse and being homeless. The patient is thin and has temporal wasting and exposed ribs. He has an albumin of 1.9 g/dL. A nasogastric tube was placed on admission, and he was started on total parenteral nutrition (TPN). Which of the following

albumin levels are associated with an increased surgical risk?

- A. Esophagectomy <3.75 g/dL, gastrectomy <3.25 g/dL, colectomy <2.5 g/dL
 - B. Esophagectomy <3.25 g/dL, gastrectomy <3.00 g/dL, colectomy <2.5 g/dL
 - C. Esophagectomy <2.5 g/dL, gastrectomy <3.25 g/dL, colectomy <3.75 g/dL
 - D. Esophagectomy <3.75 g/dL, gastrectomy <2.5 g/dL, colectomy <3.25 g/dL
 - E. Esophagectomy <3.25 g/dL, gastrectomy <2.5 g/dL, colectomy <2.5 g/dL
3. A 48-year-old woman is in the hospital because of nausea, vomiting, and abdominal pain. She has a history of multiple abdominal surgeries for small bowel obstruction. On admission, she was quite thin with temporal and thenar muscle wasting. Her albumin level was 1.7 g/dL. A nasogastric tube was inserted and she has been receiving TPN for 2 days. You are now called by her nurse because, in addition to nausea and abdominal pain, she's begun to feel short of breath and have tingling in her fingers. She suddenly goes into cardiac arrest. Laboratory values now show a potassium level of 2.4 mEq/L, a magnesium level of 1.3 mEq/L, a phosphorus level of 1 mg/dL, and a glucose level of 350 mg/dL. What nutritional complication may have resulted in this patient's condition?
- A. Marasmus
 - B. Refeeding syndrome
 - C. Overfeeding
 - D. Underfeeding
 - E. Kwashiorkor
4. A 46-year-old man with an enterocutaneous fistula has been maintained on TPN for several weeks. The fistula has healed and prior to removing the central line, the patient is given a unit of packed red blood cells through his central line for his chronic anemia. Two hours into his red cell infusion, a rapid response is called when the nurse discovers the patient comatose and hypotensive. What is the most likely cause of the patient's condition?
- A. Hypokalemia
 - B. Transfusion reaction
 - C. Hypoglycemia
 - D. Air embolus
 - E. Catheter-related sepsis
5. A 58-year-old female is involved in a motor vehicle collision. She sustains multiple broken ribs, a grade 2 (nonsurgical) splenic laceration, and a stable pelvic fracture. Which of the following serum proteins is increased as result of her traumatic injury?
- A. Albumin
 - B. Transthyretin
 - C. Transferrin
 - D. Retinol-binding protein
 - E. CRP

Answers and Explanations

1. Answer: C

Current nutrition guidelines recommend that EN be started early, within the first 24 to 48 hours of ICU and hospital admission because there is a “window of opportunity” that exists following a hypermetabolic insult. Early feedings are associated with less gut permeability and diminished activation and release of inflammatory cytokines. The impact of early EN on patient outcome appears to be a dose-dependent effect. Low rate feeding, often termed “trophic” feeds (10 to 30 mL/hour), may be sufficient to prevent mucosal atrophy, but it is insufficient to achieve the usual endpoints desired from EN therapy. All efforts should be made to achieve goal EN feedings in hemodynamically stable patients, but if this is not feasible, initiation of PN should be considered to prevent excessive energy and protein deficits. For more information on this topic, please see the section on Parenteral Nutrition: Advantages and Disadvantages.

2. Answer: A

There is a linear increase in complications in patients undergoing elective GI surgery, because preoperative albumin decreases from normal to levels below 2.0 g/dL. Patients undergoing esophagectomy appear at risk if albumin drops below 3.75 g/dL. Complications increase in patients undergoing gastrectomy or pancreatic surgery when preoperative albumin levels drop below 3.25 g/dL. Patients undergoing elective colectomy have little increase risk unless preoperative albumin levels drop below 2.5 g/dL. For more information on this topic, please see the section on Assessment of Nutritional Status.

3. Answer: B

Refeeding syndrome occurs when chronically starved patients lose the ability to tolerate acute changes in volume or caloric load. This results in a constellation of fluid, micronutrient, electrolyte, and vitamin imbalances within the first hours to days following nutrient infusion. These patients are typically hypokalemic, hypophosphatemic, hypomagnesemic, and hyperglycemic. This may result in symptoms that include hemolytic anemia, respiratory distress, paresthesias, tetany, and cardiac arrhythmias including sudden cardiac death. For more information on this topic, please see the section on Complications of Initiating Nutritional Therapy.

4. Answer: C

When long-term infusion of highly concentrated glucose solutions is suddenly discontinued, the increased endogenous insulin levels precipitate hypoglycemia. A blood transfusion would be more likely to elevate rather than depress potassium levels. Transfusion reactions cause fever, back pain, hemolysis, and hypotension, but not coma. The air embolus could cause both shock and unconsciousness and is unlikely to be associated with a blood transfusion. Catheter-related sepsis could induce fever and hypotension, but not coma. For more information on this topic, please see the section on Transition from Parenteral to Enteral Nutrition.

5. Answer: E

CRP increases with stress (inflammation, infection, etc.). Albumin, prealbumin (transthyretin), transferrin, and retinol-binding protein are negative acute-phase reactants. For more information on this topic, please see the section on Protein.

Surgical Bleeding: Bleeding Disorders, Hypercoagulable States, and Replacement Therapy in the Surgical Patient

Hollis W. Merrick III, Jared M. Huston, Timothy A. Pritts, Carlos Ramirez Sanchez, and Mary R. Smith

Bleeding may occur during surgical procedures. Although the volume of blood lost is usually not large enough to create a major problem, certain operations are invariably associated with large blood losses that may impair the normal hemostatic process. Additionally, some patients with congenital or acquired disorders of hemostasis require elective or emergency surgery. Therefore, surgeons must be prepared for significant blood losses that may have an adverse effect on patient recovery, and they must be able to manage blood loss in their patients. Careful screening for bleeding risks can detect bleeding disorders before surgery and allow for correction to avoid major bleeding problems during and after surgery (Table 4-1). In addition, surgeons must be knowledgeable about common bleeding disorders and causes of hypercoagulable states, the components of blood replacement, and the problems associated with the transfusion of blood products.

TABLE 4-1 Preoperative Evaluation for Bleeding and Clotting Disorders

Study	When Performed
History	In all patients as part of routine preoperative evaluation
Physical examination	As part of routine preoperative evaluation
Laboratory studies: aPTT, PT, bleeding time (less commonly used) or whole blood platelet function, thrombin time	In patients with evidence of bleeding disorders or in whom excessive bleeding is anticipated because of the nature of the surgery

aPTT, activated partial thromboplastin time; PT, prothrombin time.

CAUSES OF EXCESSIVE SURGICAL BLEEDING

Most patients are hemostatically normal before they enter the operating room. However, in some patients with large blood losses, generalized oozing is noted after a period of time. In addition, some operations (e.g., cardiopulmonary bypass, aortic surgery, liver transplant surgery, prostate surgery, construction of portacaval shunts, trauma) are frequently associated with large blood losses.

Preexisting Hemostatic Defects

Preexisting hemostatic defects should be suspected when a prior history of bleeding exists or when abnormal bleeding begins within the first 30 minutes of the operative period. Bleeding disorders may be congenital (Table 4-2) or acquired (Table 4-3).

TABLE 4-2 Congenital Bleeding Disorders		
	Hemophilia A	Von Willebrand Disease
Incidence	25 per 100,000 in the United States	1% of U.S. population
Pathophysiology	Reduced or absent factor VIII activity. Factor VIII molecule is present.	Reduced factor VIII activity and von Willebrand activity
Site of bleeding	Joints and intramuscular	Mucocutaneous
Inheritance	X-linked	Autosomal dominant
Patients	Only males	Males and females
Laboratory studies	Prolonged aPTT	Prolonged aPTT
	Normal PT	Normal PT
	Normal platelet function	Abnormal platelet function

aPTT, activated partial thromboplastin time; PT, prothrombin time.

TABLE 4-3 Causes of Acquired Bleeding Disorders
Advanced liver disease
Anticoagulation therapy
Acquired thrombocytopenia
Platelet-inhibiting drugs
Uremia
Over-the-counter medications, e.g., herbal supplements
DIC
Primary/secondary fibrinolysis

DIC, disseminated intravascular coagulation.

All anticoagulants and platelet-inhibiting drugs carry the risk of inducing bleeding in any patient. The most common anticoagulants that are currently in use include the vitamin K antagonist warfarin and heparins, both unfractionated and low molecular weight. A new class of anticoagulants, direct factor Xa inhibitors (e.g., fondaparinux [Arixtra]), are being used in specific settings but are likely to have expanded uses in the future. Direct thrombin inhibitors, such as argatroban (Acova) and bivalirudin (Angiomax), have limited indications; in particular, these drugs are used to treat patients with heparin-induced thrombocytopenia. The most commonly used platelet-inhibiting drugs are aspirin and clopidogrel (Plavix), both of which cause irreversible inhibition of platelet function. Because of the increased risk of bleeding associated with all anticoagulants and platelet-inhibiting drugs, great care must be exercised in the use of these drugs (Table 4-4).

TABLE 4-4 Mechanism of Action and Monitoring of Anticoagulants

Mechanism of Action	Anticoagulant	Laboratory Monitoring
Xa inhibition and thrombin inhibition	Unfractionated heparin	aPTT or anti-Xa activity
Xa inhibition	Low-molecular-weight heparin (Lovenox), apixaban (Eliquis), edoxaban (Lixiana), rivaroxaban (Xarelto), fondaparinux (Arixtra)	Anti-Xa activity
Production of inactive vitamin K-dependent clotting factors IX, X, VII, II (1972)	Warfarin (Coumadin)	PT, INR
Thrombin inhibition	Argatroban (Acova), dabigatran (Pradaxa), bivalirudin (Angiomax)	aPTT, TCT

aPTT, activated partial thromboplastin time; INR, international normalized ratio; PT, prothrombin time; TCT, thrombin clotting time.

Intraoperative Complications

Several common conditions contribute to bleeding during a surgical procedure. Shock may cause or aggravate consumptive coagulopathy. Massive transfusion of stored packed red blood cells (PRBCs) alone may lead to bleeding. For this reason, standard of care has become the administration of a balanced, 1:1:1 transfusion of PRBCs, platelets, and plasma, along with cryoprecipitate and calcium for patients receiving massive transfusion of red blood cells.

Acute hemolytic blood transfusion reactions may lead to disseminated intravascular coagulation (DIC). When a patient is under general anesthesia, there may be no clues that incompatible blood has been infused until the onset of generalized bleeding as a result of DIC. The usual symptoms of an incompatible blood transfusion (e.g., agitation, back pain) are not apparent under general anesthesia. Hemoglobinuria and oliguria provide additional clinical evidence of DIC.

Intraoperative bleeding from needle holes, vascular suture lines, or extensive tissue dissection can often be controlled through the use of local hemostatic agents. These include gelatin sponge (e.g., Gelfoam), oxidized cellulose (Surgicel), collagen sponge (Helistat), microfibrillar collagen (Avitene, Hemotene), topical thrombin (with or without topical cryoprecipitate), topical ϵ -aminocaproic acid (EACA), and topical aprotinin.

Massive Hemorrhage and Damage-Control Resuscitation

Massive hemorrhage following injury is defined as bleeding requiring a transfusion of 10 or more units of PRBCs in 24 hours or more than 4 units in 1 hour, replacement of a patient's entire blood volume in 24 hours or >50% in 4 hours, or a rate of blood loss >150 mL/minute with hemodynamic instability. Early recognition and treatment of patients with massive hemorrhage is critical to survival. Predictors of massive transfusion requirements include emergency room systolic blood pressure ≤ 90 mm Hg, heart rate ≥ 120 beats/minute, positive Focused Assessment with Sonography for Trauma scan, and penetrating injury.

Treatment of massive hemorrhage has evolved dramatically over the past 10 to 15 years. The impetus for this change is a better understanding of acute traumatic coagulopathy (ATC), also known as trauma-induced coagulopathy. ATC is present on admission in approximately 25% of major trauma patients, occurs independently of injury severity, and is associated with a 4-fold higher mortality rate. ATC results from

inadequate tissue perfusion, not excessive consumption of circulating clotting factors. Elevated plasma thrombomodulin (a marker of endothelial damage) and decreased protein C concentrations result in hyperfibrinolysis.

Damage-control resuscitation (DCR) is a comprehensive strategy to guide the care of critically injured bleeding trauma patients. Its main objective is to minimize blood loss until definitive hemostasis is achieved. Essential principles of DCR include early hemorrhage control during transport and avoidance of delays in surgical or angiographic hemostasis. Damage-control surgery involves an abbreviated initial operation to stop bleeding and ongoing bacterial contamination, followed by a more definitive procedure after resuscitation and stabilization in the intensive care unit. This approach is the current standard of care for patients with severe abdominal, thoracic, pelvic, and extremity injuries, and it results in significantly improved survival. Other important principles include delayed aggressive volume resuscitation and targeted low-normal blood pressure (permissive hypotension), which can help avoid hypothermia and hemodilution stemming from excess crystalloid administration.

Massive transfusion protocols (MTPs) are perhaps the most widely studied DCR intervention. The optimal ratio of plasma, platelets, and PRBCs to achieve hemostasis and prevent death from exsanguination is 1:1:1. Supplementary calcium should be given with every 2 units of PRBCs. Evidence suggests that the implementation of MTPs improves patient survival, reduces blood product usage, and reduces treatment costs. Adjuncts to MTPs include recombinant factor VIIa (rVIIa) to augment clot formation, tranexamic acid (TXA) to inhibit fibrinolysis, and functional laboratory measures of coagulation to guide resuscitation, such as thromboelastography. Administration of rVIIa may reduce the need for massive transfusions, but there is no significant mortality benefit. Because of a favorable side effect profile when used within 3 hours after injury, TXA is conditionally recommended for severely bleeding adult trauma patients.

TXA competitively inhibits the activation of plasminogen to plasmin, resulting in its antifibrinolytic activity. It is indicated for use as a treatment or prophylaxis for profuse bleeding in traumas, major surgeries, and dental extractions in hemophiliacs.

Postoperative Bleeding

Fifty percent of postoperative bleeding is caused by inadequate hemostasis during surgery. Residual heparin that remains after cardiopulmonary or peripheral vascular bypass surgery can cause significant oozing or overt bleeding. Shock due to any cause that results in consumptive coagulopathy can lead to significant postoperative bleeding. Altered liver function after partial hepatectomy is often associated with bleeding. If a large portion of the liver is removed, the remaining liver may need 3 to 5 days to increase its production of clotting factors sufficiently to support hemostasis. Acquired deficiency of the vitamin K–dependent clotting factors (II, VII, IX, and X) can develop in patients who are poorly nourished and are receiving antibiotics. Supplementation with vitamin K in postoperative patients who are not able to adequately nourish themselves is essential to avoid the development of these clotting factor deficiencies. Factor XIII deficiency is an uncommon disorder but must be considered as a possible cause for delayed postoperative bleeding. In this case, bleeding occurs 3 to 5 days after surgery. The diagnosis of this deficiency is confirmed by a factor XIII assay.

Disseminated Intravascular Coagulation

In any patient with postoperative bleeding, the possibility of DIC must be considered as a possible cause. This is particularly true if there is severe infection or shock. DIC is characterized by intravascular coagulation and thrombosis that is diffuse rather than localized at the site of injury. This process results in the systemic deposition of platelet–fibrin microthrombi that cause diffuse tissue injury. Some clotting factors may be consumed in sufficient amounts to eventually lead to diffuse bleeding. DIC may be acute or clinically asymptomatic and chronic. The etiology of DIC may be any of the following: (1) the release of tissue debris into the bloodstream after trauma or an obstetrical catastrophe; (2) the introduction of intravascular aggregations of platelets as a result of activation by various materials, including ADP and thrombin (which may explain the occurrence of DIC in patients with severe septicemia or immune complex disease); (3) extensive endothelial damage, which denudes the vascular wall and stimulates coagulation and platelet adhesion (as seen in patients with widespread burns or vasculitis); (4) hypotension that leads to stasis and prevents the normal circulating inhibitors of coagulation from reaching the sites of the microthrombi; (5) blockage of the reticuloendothelial system; (6) some types of operations that involve the prostate, lung, or malignant tumors; (7) severe liver disease; and (8) brain trauma or surgery because the brain is rich in thromboplastin, which activates clotting if released into the circulation.

The diagnosis of DIC is established by the detection of diminished levels of coagulation factors and platelets. The following laboratory results may be useful in diagnosing DIC: (1) prolonged activated partial thromboplastin time (aPTT); (2) prolonged prothrombin time (PT); (3) hypofibrinogenemia; (4) thrombocytopenia; and (5) the presence of fibrin and fibrinogen split products and positive D-dimers. The presence of fibrin and fibrinogen split products is caused by activation of the fibrinolytic pathway in response to activation of the clotting pathway. The D-dimer is a product of fibrin digestion by the fibrinolytic process.

The most important aspect of the treatment of DIC is to remove the precipitating factors (e.g., treating septicemia). If DIC is severe, replacement of coagulation factors is required to correct the coagulation defect. Cryoprecipitate is the best method for replacement of a profound fibrinogen deficit. Platelet transfusions may also be required. Fresh frozen plasma (FFP) is useful for replacing other deficits that are identified, but it must be used judiciously if volume overload is a potential problem.

Bleeding Disorders Caused by Increased Fibrinolysis

Postsurgical bleeding may also be caused by disorders leading to increased fibrinolysis.

Primary fibrinolysis is a disorder that occurs when the fibrinolytic pathway is activated, leading to the production of plasmin without antecedent activation of the coagulation pathways. Most commonly, primary fibrinolysis occurs after fibrinolytic therapy with drugs such as tissue plasminogen activator, which are used to lyse coronary artery or peripheral artery thromboses. Primary fibrinolysis is also seen in conjunction with surgical procedures on the prostate, which is rich in urokinase. It also occurs in patients with severe liver failure. Very rare disorders of inhibitors of the fibrinolytic pathway (e.g., congenital deficiencies of α_2 -antiplasmin) can also cause primary fibrinolysis. The treatment of these disorders is best accomplished by eliminating the precipitating cause, such as discontinuing lytic therapy. Because the half-life of lytic agents is short (in minutes), bleeding usually stops rapidly.

If primary fibrinolysis becomes severe, EACA can be used for therapy. This drug must be used cautiously because it blocks the fibrinolytic pathway and may predispose the patient to thrombotic events.

Secondary fibrinolysis is most often seen in response to DIC. The coagulation pathways are activated, followed by the fibrinolytic pathway. Manifestations of this activation in laboratory tests include hypofibrinogenemia and the presence of fibrin split products and positive D-dimers. As the DIC is corrected, the secondary fibrinolysis resolves.

Hypercoagulable States in the Surgical Patient

Thromboembolism may occur for a number of reasons during the course of surgery and in the postoperative period (Table 4-5). Both congenital and acquired disorders can put surgical patients at risk for venous thromboembolism (VTE). The evaluation of patients for surgery must include an assessment of the degree of risk the patient has for a VTE event. Virtually all surgery carries varying degrees of risk for VTE, from minimal to highly significant. A number of steps are essential in the assessment of the degree of risk in a patient.

TABLE 4-5 Differential Diagnosis of Hypercoagulable States by Site of Thrombosis	
Arterial Thrombosis (e.g., Myocardial Infarction)	Venous Thrombosis (e.g., VTE)
Common: Antiphospholipid syndrome	Common: Factor V Leiden
Prothrombin 20210 mutation	Prothrombin 20210
HIT Syndrome	Protein C deficiency
Uncommon: Elevated PAI-1 activity	Protein S deficiency
Hyperhomocysteinemia (strokes in children)	Antithrombin deficiency
tPA Deficiency	Uncommon: Hyperhomocysteinemia (uremic patients)
Anomalous coronary arteries	Factor XII deficiency
Vasculitis	Trauma
	Immobilization
	Pregnancy, oral contraceptive therapy, or hormone replacement therapy

HIT, heparin-induced thrombocytopenia; PAI, plasminogen activator inhibitor; tPA, tissue plasminogen activator; VTE, venous thromboembolism.

The most important first step in the assessment of VTE risk is the medical history of the patient. The information to be obtained should address the following points: Has the patient suffered a VTE event before the age of 40 or had an unprovoked VTE event at any age? A recurrent VTE event at any age can be a harbinger of a hypercoagulable state, as can a thrombosis occurring at an unusual site (e.g., mesenteric vein thrombosis). Perhaps one of the most important points in the history is the family history, which can provide helpful clues about the risks for VTE in any patient. A significant positive family history can guide one to evaluate patients for inherited hypercoagulable risk factors.

A positive history for thrombosis associated with pregnancy, oral contraceptives, or hormone replacement therapy should alert practitioners to the possibility of an underlying hypercoagulable state. The specific

complications of pregnancy that one must address in the history include recurrent fetal loss, fetal growth retardation, preeclampsia, or eclampsia. Each of these disorders can be an indicator of any underlying hypercoagulable state.

Management of Hypercoagulable States

Therapy for hypercoagulable states is primarily directed at (1) interfering with the coagulation pathways (with heparin, warfarin, or both) and (2) interfering with platelet function (with aspirin, clopidogrel, or other platelet-inhibiting drugs). Therapy must be individualized both to the patient and to the site and severity of the thromboembolism. Great caution must be exercised when using warfarin in patients with protein C deficiency. These patients may develop “Coumadin-induced skin necrosis” if a long overlap period with heparin is not performed. This long overlap allows the metabolism of all vitamin K–dependent proteins to reach a steady state. The duration of anticoagulation therapy requires careful consideration, and the risks and benefits of protracted anticoagulation therapy must be weighed against potential benefits.

During the perioperative period, therapy for patients with a history of thromboembolism and a documented hypercoagulable state must be planned carefully by both the surgeon and the hematologist. Low-dose heparin (5,000 international units), subcutaneously administered, provides adequate protection from thromboembolism for short periods without compromising surgical hemostasis. Alternatively, low–molecular-weight heparin prophylaxis may be used. For patients with a documented hematologic risk factor for thrombosis who have never had a thromboembolic event, prophylaxis with pneumatic compression boots or low-dose heparin is adequate. Deep vein thrombosis prophylaxis is also covered in detail in Chapter 1, Perioperative Evaluation and Management of Surgical Patients.

Special Populations

Several subgroups of commonly encountered patients have unique needs with regard to bleeding and clotting. Pregnant females experience an expansion of circulating blood volume with a relative anemia, but elevated levels of factor VIII, fibrinogen, and other clotting factors. Clotting and pulmonary embolism are the leading causes of death in pregnant females. This risk is highest during the third trimester and after delivery. Low–molecular-weight and unfractionated heparins are the preferred modalities of anticoagulation therapy in pregnant women.

Physiologically, healthy children and adolescents differ little from their adult counterparts.

Aging does not bring about any major changes to the hemostatic system; however, it is associated with increasing disease burden and decreased physiologic reserves. For this reason, when hemorrhage and coagulopathy do occur in elderly persons, the event is typically more serious and associated with worse outcomes.

Patient with cirrhosis, acute liver failure (including “shock liver” and hepatitis), and other liver dysfunctions have a metabolic coagulopathy as a result of decreased protein production. The international normalized ratio (INR) test is the modality of choice for measuring synthetic liver function. Bilirubin, ammonia, and transaminase levels are not useful measurements in determining coagulopathy for patients with liver disease. Paradoxically, patients with liver disease may experience inappropriate bleeding or clotting, or even both simultaneously, because of a derangement of both anticoagulant and procoagulant processes.

Patients with renal failure are more prone to bleeding events primarily because of platelet malfunction

secondary to uremia. Anticoagulants used during the dialysis process, a buildup of medications because of decreased renal drug elimination, and dilutional anemia also play a role in the increased risk of bleeding for these patients. Dialysis may help correct these issues but cannot ultimately eliminate them. Patients on dialysis are also at risk for thrombotic events because of chronic platelet activation caused by platelet contact with synthetic surfaces within the dialysis machine or the surgical graft for venous access.

BLOOD COMPONENT THERAPY

Typing and Cross-Matching of Blood Components

There are over 600 known red blood cell antigens organized into 22 blood group systems. Only two groups have immunologic relevance: the ABO and Rhesus groups. An individual must receive ABO/Rh-matched blood. ABO incompatibilities are the most common cause of fatal transfusion reactions.

Cross-matching is performed after ABO/Rh typing. It is a process whereby serum from the recipient is mixed with the red blood cells from the donor. Antibodies to donor red cells present in recipient serum will cause a positive crossmatch and preclude transfusion of those donor cells to this recipient.

Transfusion of Red Blood Cells

Red blood cell transfusions are available as (1) whole blood, (2) PRBCs, (3) washed red blood cells, (4) leukoreduced red blood cells, and (5) divided or pediatric unit red blood cells. There are no firm current indications for the transfusion of whole blood, with the exception of the need for massive transfusion or the need for lifesaving transfusion when component therapy is not available. Washed and leukoreduced red-cell preparations are used to transfuse red cells to patients who have had hypersensitivity or nonhemolytic febrile transfusion reactions to ordinary PRBCs, and for transplant patients. Transfusion of PRBCs is indicated when the red blood cell mass is decreased (as reflected in the hemoglobin concentration and/or hematocrit level) with a subsequent compromise of oxygen delivery to tissues and organs. The decision to transfuse, and the amount of blood to be transfused, is multifactorial and must be individualized on the basis of a number of factors, including (1) the reason for anemia; (2) the degree and acuity/chronicity of anemia; (3) underlying medical conditions, particularly cardiac, pulmonary, and renal disease; (4) anticipated future transfusion requirements; and (5) hemodynamic instability.

PRBCs are typically stored between 1°C and 6°C. The red blood cells have a shelf life of approximately 42 days. One unit of PRBCs contains about 200 mL of red cells and 30 mL of plasma in a total volume of about 310 mL. The hematocrit of a typical unit of PRBCs is approximately 57%. Transfusion of one unit of PRBC into an average 70-kg person can be expected to raise the hematocrit by 3% and the hemoglobin concentration by 1 g/dL.

Transfusion Triggers

It is important to note that anemia alone is not an indication for transfusion in most populations; rather, the symptoms related to the anemia may trigger the decision to transfuse. Numerous retrospective studies in a variety of patient populations have found an association between blood transfusion and poor patient outcome. At its core, blood product transfusions are a tissue transplant, with all of the attendant immune problems. The

decision to transfuse must be made on the basis of individual physiologic need and clinical circumstances. Patients who are actively bleeding should receive balanced transfusion on the basis of their hemodynamic state and coagulation profile.

Transfusion of Fresh Frozen Plasma

Indications for transfusion of FFP include patients with laboratory evidence of multiple coagulation factor deficiency (e.g., abnormally elevated PT or aPTT) with clinical bleeding or the need for an invasive procedure. Coagulation factor deficiencies can result from dilutional coagulopathy following massive transfusion or resuscitation, congenital synthesis defects, anticoagulant medications such as warfarin or heparin, liver disease, malnutrition, and other acquired disorders.

Transfusion of Platelets

Platelet transfusion is indicated for patients who have clinical bleeding, and either an absolute thrombocytopenia or a relative thrombocytopenia due to platelet dysfunction. Platelet dysfunction often occurs as a result of medical conditions, such as renal failure, or as a result of medications such as nonsteroidal anti-inflammatory drugs and clopidogrel (Plavix). Patients with normal platelet function typically do not experience clinical bleeding until the absolute platelet count drops to 30,000 to 50,000 platelets/ μL and often even lower than this. In contrast, patients with dysfunctional platelets will often manifest clinical bleeding with platelet counts in the normal range. Additional information regarding the need for platelet transfusion can be obtained from a whole blood platelet function testing. Platelet suspensions contain some plasma and few red blood cells or leukocytes. The therapeutic effect of platelet transfusion depends upon the patient's pathologic state, existing platelet count, level of platelet function, weight of the patient, and the number of platelet concentrates transfused. The absolute rise in platelet count is also variable. A typical transfusion of six platelet concentrates can be expected to raise the platelet count by approximately 50,000 to 100,000 platelets/ μL .

Clinical Use of Activated Recombinant Factor VII

Evidence is growing in support of rFVIIa use to correct some factor deficiencies and clinical bleeding caused by consumptive coagulopathies, such as those associated with massive transfusions in association with trauma and surgery.

Complications of Blood Component Therapy

Transfusion of blood and blood components is safe and efficacious when used for the correct indications. However, transfusion is not without risk. There are multiple potential side effects associated with transfusion. These can be divided into (1) metabolic derangements, (2) immunologic reactions, (3) infectious complications, (4) volume overload, and (5) pulmonary complications. There are also special considerations for transfusion of large amounts of blood products over a short period of time, such as in massive transfusion.

Metabolic Derangements

Metabolic complications of transfusion therapy are typically seen in the context of transfusion of large amounts of blood products, or transfusion of older blood products, or both. Most common are hypocalcemia,

hyperkalemia, hypokalemia, and hypothermia.

The lethal triad (Figure 4-1) consists of the interrelation of acidosis, hypothermia, and coagulopathy, and has been recognized as a significant cause of death for patients with trauma and/or massive blood loss. Successful resuscitation depends on breaking the cycle. Hypothermia, defined as core temperature $<35^{\circ}\text{C}$, is a constant problem in trauma, and may be present in a patient with otherwise normal vital signs. Hypothermia is seen in 50% of trauma patients at initial presentation. Some populations are more susceptible to hypothermia, particularly elderly patients, frail patients, pediatric patients, burn patients, diabetics, and those with thyroid dysfunction. Hypothermia results in impaired platelet function, inhibition of clotting factors, and inappropriate activation of clot breakdown. Among other rewarming strategies, warmers for fluids and blood products being infused are important, because room temperature fluids contribute significantly to hypothermia.

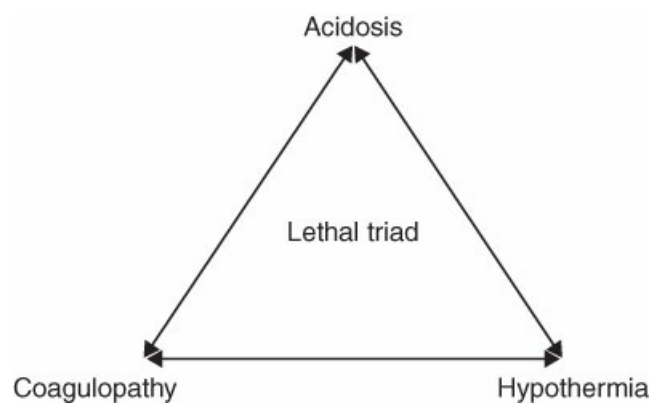

Figure 4-1 The Lethal Triad.

Acidosis, $\text{pH} < 7.35$, results in poor tissue perfusion because of decreased cardiac output. Decreased cardiac output is already present in bleeding trauma patients, independent of acidosis, from decreased preload (due to blood loss) and peripheral vasoconstriction. Decreased cardiac output results in overall tissue hypoperfusion and anaerobic metabolism, resulting in more lactic acid production and a further decrease in the pH .

Multiple factors affect coagulopathy: ongoing blood loss, cofactor consumption, dilutional coagulopathy due to intravenous (IV) fluid administration, and inadequate replacement of clotting factors. Additionally, coagulation cofactors are progressively inhibited by decreasing pH and hypothermia. Coagulopathy results in continued bleeding in trauma patients and is associated with a 4-fold increase in mortality.

The lethal triad begins and ends with bleeding, so the first step is to apply direct pressure to sites of bleeding. Take steps to maintain euthermia, and be aware that exposed patients are constantly losing heat. Resuscitate bleeding patients in a balanced fashion with blood products. Crystalloid solutions are low in pH (5.5 for “normal” saline), contribute to dilutional coagulopathy, and are often administered cold. Thus, crystalloid use should be minimized and infused through a warmer whenever possible. By addressing all three factors in the lethal triad simultaneously, the cycle can be broken and the patient salvaged.

Immunologic Transfusion Reactions

Although ABO and Rh compatibility testing and cross-matching can obviate some of the more serious transfusion reactions, minor untested and unidentified antigens and antibodies can still precipitate

immunologic reactions (Table 4-6). Immunologic transfusion reactions are (1) febrile reactions, (2) acute and delayed hemolytic transfusion reactions, (3) thrombocytopenia, (4) anaphylactic shock, (5) urticaria, (6) graft-versus-host disease, and (7) immune suppression.

TABLE 4-6 Management of Transfusion Reactions		
	Reaction	Management
Minor transfusion reaction	Fever, rash, urticaria	Observation, antihistamines
Major transfusion reaction	Fever, chills, hypotension, bleeding in previously dry areas, hemoglobinuria, decreased urine output	Immediate cessation of transfusion; the unit of blood should be sent back to the blood bank for recrossmatch, volume expanders, pressors (mannitol, Lasix)

Febrile reactions are the most common immunologic transfusion reactions. These reactions typically occur as a result of antileukocyte antibodies. Symptoms and signs include fever, chills, and tachycardia. Hemodynamic instability can occur in severe cases. Patients with minor reactions can be managed expectantly, and the therapy is largely supportive. The transfusion should be stopped. Pretreatment with aspirin, antipyretics, and antihistamines can prevent future reactions. Alternatively, transfusion of leukocyte-reduced red cells can also be effective.

Acute hemolytic reactions can vary in severity from minor to catastrophic. Most hemolytic reactions occur as a result of a clerical error and transfusion of ABO-mismatched blood. They can begin quickly with administration of as little as 50 mL of donor blood. Symptoms include sensation of hot or cold, flushing, chest pain, and low back pain. Signs include fever, hypotension, tachycardia, hematuria, hemoglobinuria, bleeding, and possibly acute renal failure. Successful management of hemolytic transfusion reactions rests on early diagnosis and prompt intervention. The transfusion must be immediately stopped. The remaining transfusion blood and a sample of the patient's blood are returned to the laboratory for retyping and cross-matching. Transfused and patient blood is also sent for culture to differentiate from contamination. Care is primarily supportive. Hemodynamic instability is treated with volume expansion and pressors, if necessary. Some clinicians recommend administration of mannitol and/or loop diuretics, such as furosemide, to maintain urine output. Severe renal failure may require hemodialysis.

Graft-versus-host disease occurs when immunosuppressed patients receive donor leukocytes in blood component therapy. These cells are unrecognized as foreign cells by the recipient, and they mount an immune response against recipient tissues. Onset of symptoms is often delayed for weeks and includes fever, rash, liver dysfunction, and diarrhea. This can be prevented by using leukocyte-reduced red cells and/or irradiated red cells.

Transmission of Infectious Agents

Transmission of infectious agents following transfusion is rare but not zero. Blood can transmit infections caused by bacteria, viruses, and parasites.

Transfusion-Related Acute Lung Injury

Transfusion-related acute lung injury (TRALI) occurs in about 1 out of every 5,000 transfusions. It can occur with transfusion of any blood component, but is most common with transfusions that contain plasma, such as FFP or platelets. TRALI is characterized by noncardiogenic pulmonary edema following transfusion. The inciting event in TRALI is unknown, but likely immunologic. Onset of pulmonary edema and respiratory insufficiency is generally within 1 to 2 hours of beginning the transfusion, but it can happen up to 6 hours after a transfusion. Recently, a delayed TRALI syndrome has been recognized, in which onset may be delayed up to 72 hours after transfusion. Treatment of TRALI is supportive.

SUGGESTED READINGS

Cannon JW. Hemorrhagic shock. *New Engl J Med*. 2018;378:370–379.

Carson JL, Triulzi DJ, Ness PM. Indications for and adverse effects of red-cell transfusion. *New Engl J Med*. 2017;377:1261–1272.

Delaney M, Wendel S, Bercovitz RS, et al. Transfusion reactions: prevention, diagnosis, and treatment. *Lancet*. 2016;388: 2825–2836.

Orfanakis A, Deloughery T. Patients with disorders of thrombosis and hemostasis. *Med Clin North Am*. 2013;97:1161–1180.

Smith M, Wakam G, Wakefield T, Obi A. New trends in anticoagulation therapy. *SurgClin North Am*. 2018;98:219–238.

Sample Questions

Questions

Choose the best answer for each question.

1. A 21-year-old male patient arrives to the trauma bay with multiple gunshot wounds. After initial resuscitation, the patient is taken to the operating room for exploratory laparotomy. Within the next 4 hours, the patient receives more than 10 units of packed RBCs and 2 g of IV calcium. The patient continues to have diffuse oozing from surgical sites and venous access sites. Labs are remarkable for an aPTT of 100 sec, INR of 5, and a platelet count of 20,000. What is the MOST likely cause of this patient coagulopathy?
 - A. Acute hemolytic transfusion reaction
 - B. Dilutional coagulopathy
 - C. Antiplatelet medication use at home
 - D. Citrate-induced hypocalcemia
 - E. Von Willebrand disease
2. A 55-year-old woman is scheduled for a craniotomy to remove a brain tumor. She has a history of hypertension and hypercholesterolemia, and she underwent coronary artery angioplasty with a stent placed 6 months ago. Current medications include enalapril, pravastatin, and clopidogrel. Which one of the following tests would most likely be prolonged?

- A. aPTT
 - B. Platelet function screening test
 - C. PT
 - D. Thrombin time
 - E. Activated clotting time
3. A 50-year-old man is started on IV heparin for a peripheral arterial thrombosis. Three days later, it is noted that his platelet count has dropped from 200,000 to 35,000. What is the next best step in management?
- A. Discontinue heparin and administer argatroban
 - B. Continue heparin and administer argatroban
 - C. Discontinue heparin and administer aspirin
 - D. Discontinue heparin and administer warfarin (Coumadin)
 - E. Continue heparin and administer a platelet transfusion
4. A patient is scheduled to undergo open abdominal aortic aneurysm repair. During preoperative testing, it is determined that his blood type is B negative. Which of the following statements is true about this patient?
- A. He has circulating antibodies to Rh antigens
 - B. He has circulating antibodies to A antigens
 - C. He has circulating antibodies to B antigens
 - D. He has no circulating antibodies to ABO antigens
 - E. His red blood cells have A antigens
5. A 65-year-old woman with severe symptomatic anemia secondary to chronic renal disease is being transfused with PRBCs. After 10 minutes of transfusion, she begins to complain of back pain, chest pain, and shortness of breath. The most likely diagnosis is which of the following?
- A. TRALI
 - B. Delayed hemolytic transfusion reaction
 - C. Acute hemolytic transfusion reaction
 - D. Transfusion-related volume overload
 - E. Transfusion-related hyperkalemia

Answers and Explanations

1. Answer: B

Massive transfusion of red blood cells may lead to bleeding because of dilution of clotting factors and platelets. Massive transfusion has been variously defined. The two most common definitions are >10 units of PRBCs in 24 hours or replacement of whole blood volume <24 hours. Proper MTPs consist of transfusing in a 1:1:1 ratio of RBC, plasma, and platelet units.

The patient has no symptoms of an acute hemolytic transfusion reaction such as low back pain and

flushing, and there is no reported hematuria, tachycardia, or hypotension. There is no history of antiplatelet drugs being taken at home. Citrate-induced hypocalcemia is not associated with bleeding but may be associated with cardiac arrhythmias. The patient's coagulation studies are not consistent with Von Willebrand Disease as the PT/INR is elevated and the platelet count is low; both of these parameters are normal in Von Willebrand Disease. For more information on this topic, please see the section on Immunologic Transfusion Reactions.

2. Answer: B

Clopidogrel is a platelet-inhibiting medication that is often used after the placement of intravascular stents to prevent thrombosis. Like aspirin (ASA), clopidogrel is nonreversible; therefore, it should be stopped 7 to 10 days before surgery if normal coagulation is required. Abnormal platelet function screening tests are often associated with platelet dysfunction. The aPTT (intrinsic and common pathways), PT (extrinsic and common pathway), and thrombin time (formation of fibrin from fibrinogen) evaluate specific aspects of the coagulation cascade.

3. Answer: A

Heparin-induced thrombocytopenia (HIT) is a hypercoagulable state manifested by arterial and venous thromboses. HIT occurs as a result of antibody formation to heparin-platelet complexes and results in thrombocytopenia because of intravascular platelet activation and aggregation. There is no indication for platelet transfusion. HIT can occur because of administration of any type of heparin. Patients must be anticoagulated with an alternate agent such as argatroban or fondaparinux. In this setting, starting warfarin (Coumadin) without starting one of these alternate agents is contraindicated, because the initiation of warfarin therapy is associated with a transient hypercoagulable state. For more information on this topic, please see the section on Hypercoagulable States in the Surgical Patient.

4. Answer: B

Multiple blood cell antigens exist; however, the ABO and Rh antigens are most clinically relevant. When a person has blood type B, it means his red cells have the B antigen. His plasma will have antibodies to the A antigen. Patients who are Rh negative will not have circulating antibodies to the Rh antigens unless they have been previously exposed (e.g., during pregnancy of an Rh-negative mother with an Rh-positive fetus). Hence, in this case, although he is Rh negative, he will not have circulating Rh antibodies. For more information on this topic, please see the section on Blood Component Therapy: Typing and Cross-Matching of Blood Components.

5. Answer: C

Acute hemolytic transfusion reactions are usually caused by clerical error resulting in the administration of ABO-mismatched blood. Host antibodies bind to antigens in donor red blood cells resulting in hemolysis. This may result in renal failure and shock. Patients complain of shortness of breath, chest pain, and back pain. The most appropriate course of action is to stop the transfusion, provide supportive therapy, and have the blood rechecked. TRALI usually occurs after completion of transfusions. Volume overload and hyperkalemia are unlikely only minutes into a transfusion. For more information on this

topic, please see the section on Immunologic Transfusion Reactions.

Surgical Shock

Charity Evans, Zachary M. Bauman, Clairice Cooper, and Jeannette M. Capella

In 1872, S.D. Gross described shock as “a rude unhinging of the machinery of life.” The effects of the malfunction of body cellular metabolism are initially reversible, but can rapidly become irreversible, resulting in multiorgan failure and death. Shock most commonly occurs from circulatory failure, resulting in systolic hypotension (<90 mm Hg). However, cellular and organ injury may develop without systolic hypotension, and not all etiologies of hypotension cause cellular or organ injury. Therefore, definitions of shock based on the circulatory measurement of systolic blood pressure (SBP) are potentially misleading and narrow in scope.

A broader definition of shock is a state of cellular and tissue hypoxia due to reduced oxygen delivery and/or increased oxygen consumption or inadequate oxygen utilization. Oxygen and blood volume delivery fails to meet the cellular metabolic and oxygen consumption needs. Recognizing shock and restoring circulation are the primary tenets for managing the patient with shock. This chapter describes the four main types of shock—hypovolemic, distributive, obstructive, and cardiogenic—and summarizes the pathophysiology, clinical guidelines, and management strategies of shock.

PATHOPHYSIOLOGY

The main function of circulation is to deliver oxygen to the cells. Reduced tissue perfusion/oxygen delivery and/or increased oxygen consumption or inadequate oxygen utilization results in cellular hypoxia, causing cell membrane ion pump dysfunction, intracellular edema, leakage of intracellular contents into the extracellular space, and inadequate regulation of intracellular pH. This ongoing process results in a further reduction in tissue perfusion from complex humoral and microcirculatory processes that impair regional blood flow, thereby exacerbating cellular hypoxia.

The major determinants of tissue perfusion are cardiac output (CO) and systematic vascular resistance (SVR), where blood pressure (BP) = $CO \times SVR$. CO is the product of heart rate (HR) and stroke volume (SV): $CO = HR \times SV$. SV is determined by preload, myocardial contractility, and afterload. SVR is regulated by vessel length, blood viscosity, and vessel diameter. Any biologic process that changes any of these physiologic parameters will alter BP and can result in shock. Measurement of the above parameters will distinguish between the different classes of shock. Most forms of shock will involve an alteration in CO and/or SVR, as listed in Table 5-1.

TABLE 5-1 Hemodynamic Profiles of Shock in Adults

Physiologic Variable	Preload	Cardiac Function	Afterload	Tissue Perfusion
Clinical Measurement Used to Determine Physiologic Variable	Pulmonary Capillary Wedge Pressure	Cardiac Output	Systemic Vascular Resistance	Mixed Venous Oxyhemoglobin Saturation
Hypovolemic	↔ (early) or ↓ (late)	↔ (early) or ↓ (late)	↑	>65% (early) or <65% (late)
Cardiogenic	↑	↓	↑	<65%
Distributive	↔ (early) or ↓ (late)	↑ or ↓	↓	>65%
Obstructive				
PE	↔ (early) or ↓ (late)	↔ (early) or ↓ (late)	↑	>65%
Pericardial tamponade	↑	↓	↑	<65%

PE, pulmonary embolism.

Shock is often described in stages, when in actuality, it is part of a physiologic continuum that begins with an inciting event and then progresses through several stages. Early or preshock is characterized by compensatory responses to diminished tissue perfusion, which are more amenable to therapy and likely to be reversible. In shock or late-stage shock, the compensatory mechanisms become overwhelmed with emerging signs and symptoms of organ dysfunction. End-organ dysfunction refers to irreversible organ damage, MOF, and death.

HYPOVOLEMIC SHOCK

Hypovolemic shock results from reduced intravascular volume, causing a reduced preload and reduced CO. Hypovolemic shock is divided into hemorrhagic and nonhemorrhagic, with hemorrhagic being the most common. Common etiologies of hypovolemia are listed in Table 5-2. The signs and symptoms of hypovolemic hemorrhagic shock are related to the amount of intravascular volume loss and subsequent decreased preload, as seen in Table 5-3.

TABLE 5-2 Common Etiologies of Hypovolemia

Hemorrhagic	Nonhemorrhagic
• Blunt or penetrating trauma • Upper gastrointestinal bleed • Lower gastrointestinal bleed • Intra- and postoperative bleeding • Ruptured abdominal aortic aneurysm • Aortoenteric fistula • Hemorrhagic pancreatitis • Iatrogenic • Tumor or abscess erosion into major vessel • Postpartum hemorrhage, uterine, or vaginal hemorrhage	• Gastrointestinal losses from diarrhea, vomiting, or external drainage • Skin losses • Renal losses • Third space losses into extravascular space or body cavities

TABLE 5-3 Classes of Hemorrhagic Shock

	I	II	III	IV
Blood loss (%)	<15 (<750 mL)	15–30 (750–1,500 mL)	30–40 (1,500–2,000 mL)	>40 (>2,000 mL)
Pulse	<100	>100	>120	>140
Blood pressure	Normal	Normal	↓	↓↓
Pulse pressure	Normal	Normal or ↓	↓↓	↓↓
Capillary refill (s)	<2	2–3	3–4	>5 s
Respiratory rate (breaths/min)	14–20	20–30	30–40	>40
Urine output (mL/hr)	30 or more	20–30	5–10	Negligible
Mental status	Slightly anxious	Mildly anxious	Anxious and confused	Confused and lethargic

Diagnosing hypovolemic shock starts with a history and physical, which usually leads one to the cause of the hypovolemia. Hemorrhagic shock may present with trauma, with recent central venous line placement, or following major surgical or invasive procedures (particularly cardiothoracic or vascular surgical procedures). Measurement of hemoglobin (Hgb) and hematocrit (Hct) are not reliable indicators of amount of blood lost, because Hgb and Hct are measures of concentration and will remain stable in a bleeding patient until compensatory mechanisms ensue and fluid resuscitation dilutes the relative concentration of the remaining blood. Nonhemorrhagic shock may have an obvious source (gastrointestinal [GI] or renal losses) or may be more overt (third space losses). Alternatively, with severe fluid loss, hemoconcentration may occur, resulting in an elevated Hgb and Hct. Nonhemorrhagic hypovolemia may lead to electrolyte abnormalities, depending on the fluid lost. GI losses from emesis or nasogastric tube suctioning lead to a hypokalemic, hypochloremic metabolic alkalosis. GI losses from diarrhea, ileostomy output, or high-output pancreatic fistula may result in the loss of bicarbonate.

The management of hypovolemic shock is rapid volume repletion. Delaying volume repletion can lead to irreversible shock, MOF, and eventually death. Vasopressors generally should not be administered in the early stages of repletion, because they do not correct the primary problem and tend to further reduce tissue perfusion. The choice of replacement fluid depends upon the type of fluid that has been lost. In hemorrhagic hypovolemic shock, isotonic crystalloid resuscitation should be limited to 1 to 2 L of intravenous (IV) fluid, with early transition to blood and plasma. In patients who are actively bleeding, a hypotensive resuscitation approach (limiting fluid resuscitation and allowing a mild degree of hypotension) may be used until hemorrhage can be controlled. Recent evidence suggests that a 1:2 resuscitation (1 unit of plasma for every 2 units of packed blood cells) leads to less overall product transfused, improved coagulopathy, and a mortality benefit in trauma and nontrauma patients. With massive transfusion, the citrate in stored blood will lead to low free plasma calcium, so repletion is critical. Avoidance of hypothermia and correction of acidosis and coagulopathy interrupt the “lethal triad of trauma,” a known risk factor for death.

Isotonic saline solutions (Table 5-4) are the preferred fluid in nonhemorrhagic shock. Administered as a bolus of 20 to 30 mL/kg, and repeated every 5 to 10 minutes, fluid repletion should continue at the initial rate until clinical markers of resuscitation (BP, urine output, mental status, and peripheral perfusion) improve. A central venous catheter can be used to obtain central venous pressure (CVP), which can aid in monitoring resuscitation. A Swan-Ganz catheter is typically reserved for patients with underlying cardiopulmonary disease. Respiratory variation in the arterial pressure tracing in a mechanically ventilated patient can be used to estimate the adequacy of fluid resuscitation. Care must be taken to avoid fluid overload in certain patient populations (heart failure, severe malnutrition, diabetic ketoacidosis, syndrome of inappropriate antidiuretic hormone, extremes of age). Saline solutions are as effective as colloid-containing solutions and are less expensive. Lastly, the source of volume loss must also be addressed.

TABLE 5-4 Components of Different Isotonic Intravenous Fluids

	Osmolarity (mOsm/L)	pH	Na ⁺	Cl ⁻	K ⁺	Ca ²⁺	Glucose	Other
Lactated Ringer	273	6.5	130	109	4	3	–	Lactate 28
NS 0.9%	308	6.0	154	154	–	–	–	–
Albumin 5%	330	7.4	~145	–	≤2	–	–	Albumin 50 g/L
Plasmalyte	294	7.4	140	98	5	3	–	Acetate 27 Gluconate 23
Albumin 25%	330	7.4	~145	–	≤2	–	–	Albumin 250 g/L
10% Dextran 40 in NS	308	4.0	154	154	–	–	–	Dextran 100
Hetastarch 6% in NS	308	5.9	154	154	–	–	–	Hetastarch 60

NS, normal saline.

Resuscitation with sodium chloride solutions may contribute to a hypernatremic hyperchloremic metabolic acidosis. Furthermore, a lactic acidosis from marked hypoperfusion may cause a further reduction in extracellular pH below 7.10. Sodium bicarbonate may be added to the replacement fluid in this setting. However, the efficacy of such alkali therapy in lactic acidosis is uncertain, and its use remains controversial.

DISTRIBUTIVE SHOCK

Distributive shock is the direct effect of excessive vasodilatation of the peripheral vasculature resulting in the impaired distribution of blood flow. Septic shock is the most common form of distributive shock encountered; however, anaphylactic, neurogenic shock, and adrenal crisis are also among this pathophysiology.

Septic Shock

The definition of sepsis has changed over time. The original definition required a source of infection plus two or more systemic inflammatory response syndrome (SIRS) criteria (temperature > 38.5°C or <36°C, HR > 90 beats/minute, respiratory rate > 20 breaths/minute or PaO₂ < 32 mm Hg, and white blood cell count >12,000/mm³, <4,000/mm³, or >10% immature bands). SIRS criteria are not necessarily indicative of a dysregulated, life-threatening response to an infection, but rather these changes can reflect inflammation or the host response to “danger” from other insults. Table 5-5 lists common etiologies resulting in systemic inflammation.

TABLE 5-5 Etiologies of Systemic Inflammation (Partial List)

Infection (meets definition of sepsis)
Trauma
Burns
Ischemia/reperfusion: regional or total body
Pancreatitis
Drug reactions
Hemolytic transfusion reactions

The Third International Consensus Definitions for Sepsis and Septic Shock from 2016 state that sepsis is life-threatening organ dysfunction caused by a dysregulated host response to infection. This dysregulated host response separates sepsis from infection. Sepsis is identified through use of the Sequential Organ Failure Assessment (SOFA) score (Table 5-6). The SOFA score assesses six major organ systems, applying a numeric value to the level of failure for each system. A SOFA score of 0 can be assumed in patients not known to have pre-existing organ dysfunction, whereas a SOFA score of ≥2 reflects an overall inpatient mortality of 10% with suspected infection. Although a practicing physician must have knowledge of the numeric values assigned for each level of failure within each organ system, the details of this scoring system are outside the scope of this chapter. However, a quick SOFA (qSOFA) score can often be utilized at the bedside to help rapidly identify sepsis in patients with a known infection, and is limited to three variables: respiratory rate ≥ 22 breaths/minute, altered mentation, SBP ≤100 mm Hg.

TABLE 5-6 Sequential Organ Failure Assessment (SOFA) Score Criteria

SOFA Score	0	1	2	3	4
Respiratory: PaO₂/FiO₂ (mm Hg)	≥400	<400	<300	<200 and mechanically ventilated	<100 and mechanically ventilated
Coagulation: platelets ×10³/μL	≥150	<150	<100	<50	<20
Liver: bilirubin (mg/dL)	<1.2	1.2–1.9	2.0–5.9	6.0–11.9	>12.0
Cardiovascular: mean arterial pressure or administration of vasopressors required	MAP ≥ 70 mm Hg	MAP ≥ 70 mm Hg	Dopamine ≤ 5 μg/kg/min	Dopamine > 5 μg/kg/min or epinephrine ≤ 0.1 μg/kg/min or norepinephrine ≤ 0.1 μg/kg/min	Dopamine > 15 μg/kg/min or epinephrine > 0.1 μg/kg/min or norepinephrine > 0.1

			or dobutamine (any dose)		µg/kg/min
CNS: Glasgow coma scale	15	13–14	10–12	6–9	<6
Renal: creatinine (mg/dL) (or urine output)	<1.2	1.2–1.9	2.0–3.4	3.5–4.9 (or <500 mL/d)	>5.0 (or <200 mL/d)

CNS, central nervous system; MAP, mean arterial pressure.

The diagnosis of sepsis/septic shock starts with a thorough physical examination. Classically, patients will be febrile or hypothermic with tachycardia and tachypnea. Initially, the patient may appear to be warm and clammy. However, hypoperfusion and microcirculatory dysfunction from ongoing sepsis causes skin mottling and a cool sensation to touch. Furthermore, decreases in mentation, urine output, and GI motility resulting in an ileus occur with the development of sepsis/septic shock. Additionally, lab tests can assist in the diagnosis of sepsis/septic shock (Table 5-7).

TABLE 5-7 Common Laboratory Study Findings in Sepsis/Septic Shock

Laboratory Study	Common Finding in Sepsis/Septic Shock
CBC	• WBC > 12,000/mm³ or <4,000 mm³ • >10% immature bands • Thrombocytopenia
BMP	• Decreased ionized calcium level • BUN: Cr ratio >20 can indicate under resuscitation • Cl⁻, HCO₃⁻, anion gap/base excess
LFTS	• Assess if liver or biliary tract are the source of infection • Can reveal end-organ dysfunction of the liver
Coagulation studies (PT/INR, PTT, fibrinogen, TEG)	• Identify abnormalities to calculate SOFA score
Lactate level	• Elevated due to hypoperfusion
Central venous oxygen saturation (ScVO ₂)	• In early sepsis, metabolic demands will be higher, requiring more oxygen (ScVO₂ < 75%) • Advanced end-organ failure and lack of ability of the organ systems to utilize oxygen for metabolic needs (ScVO₂ > 75%)
Arterial blood gas	• Evaluates for acidosis • Guides adjustments when the patient is on a ventilator
Blood and urine cultures	• Identification of sepsis sources and guidance of antibiotic management
Procalcitonin	• Value >2 standard deviations above normal serve as a biomarker with greater specificity than other cytokines for infection

BMP, basic metabolic panel; BUN, blood urea nitrogen; CBC, complete blood count; Cr, creatinine; INR, international normalized ratio; LFTS, liver function tests; PT, prothrombin time; PTT, partial thromboplastin time; SOFA, sequential organ failure assessment; TEG, thromboelastography; WBC, white blood cell count.

Septic shock is a subset of sepsis in which the underlying circulatory and cellular/metabolic abnormalities

are so profound that the patient remains in a state of persistent hypotension (mean arterial pressure [MAP] $\leq$ 65 mm Hg) despite adequate volume resuscitation. Vasopressors may be required to achieve and maintain a MAP $\geq$ 65 mm Hg. Furthermore, by definition, these patients will have a serum lactate level >2 mmol/L. The development of septic shock is unfavorable for patients, because hospital mortality climbs to an excess of 40% in its presence.

The management of sepsis/septic shock is based on recommendations from the Surviving Sepsis Campaign, first presented in 2001, and updated and revised in 2016. The foundation for the treatment of sepsis/septic shock, first and foremost, is source control, which often times is surgical in nature. Furthermore, resuscitation and life support when the patient is critically ill must be maintained and will likely require admission to a critical care unit. Broad-spectrum antibiotics should be administered within the first hour of sepsis recognition. The risk of dying from septic shock increases by 10% per hour of delay to antibiotics, making speed of administration a therapeutic priority. Identification of the infectious source with cultures is recommended to assist in diagnosis and to inform antibiotic stewardship. Attempts should be made to obtain cultures prior to antibiotic administration; however, obtaining cultures should not delay antibiotic administration.

The remainder of therapy is tailored to the treating of the dysregulated host response and supporting homeostasis:

1. Fluid management: a 30 mL/kg crystalloid infusion in the first 3 hours of the identification of sepsis is strongly recommended to support BP. Frequent assessments of the patient's response to volume and end points of resuscitations will help guide management. Passive leg raise can be performed at the bedside but is performer dependent. Urine output greater than 0.5 mL/kg in the nonoliguric patient is a helpful determination of adequate volume status but requires the patient to be able to make urine in the first place. Furthermore, bedside ultrasonography can be utilized with good accuracy to determine intravascular fluid status assessing either collapsibility of the inferior vena cava or jugular vein. Additional endpoint goals that can be assessed to determine intravascular volume include CVP, MAP, central venous oxygen saturation (ScVO₂), and lactate clearance. Vasopressor medications are often needed to support MAP in septic shock patients and include the following:
 - Norepinephrine as the first-line agent with both vasoconstrictive and inotropic properties.
 - Epinephrine as the second-line therapy, also acting to increase both vascular tone and HR.
 - Dopamine as the third-line agent. Although it provides vasoconstrictive properties in septic shock, it also has potent chronotropic properties, resulting in significant tachyarrhythmias.
 - Phenylephrine should not be used in septic shock. Although it has potent α -agonist properties allowing for aggressive vasoconstriction, phenylephrine significantly increases the patient's afterload, causing the heart to work harder in an already significantly stressed state.
 - Vasopressin may be added as an adjunct agent in the shock state. It is a potent vasoconstrictor; therefore, dosage should never surpass 0.04 units/minute because benefits are limited and the risk for ischemia increases substantially. Furthermore, vasopressin has been shown to act synergistically, with norepinephrine and epinephrine further promoting their effect.
2. Septic shock refractory to IV fluid resuscitation and vasopressor support may require the addition of

hydrocortisone administration at 50 mg IV every 6 hours. Patients in septic shock can often develop adrenal insufficiency, and the addition of hydrocortisone may allow these patients to be weaned from vasopressor support.

3. Mechanical ventilation is often needed to support patients with septic shock. Lung protective strategies (tidal volume of 6 mL/kg) should be implemented per recommendations from the Acute Respiratory Distress Syndrome Network to prevent barotrauma or acute respiratory distress syndrome.
4. Renal replacement therapy may be required in cases of severe acute kidney injury with hyperkalemia, severe acidosis, uremia, or volume overload.

Neurogenic Shock

Neurogenic shock is most commonly a result of traumatic injury to the spinal cord at the level of the sixth thoracic vertebra and higher, estimated to occur in up to 20% of cervical spine injuries. The damage results in complete dysregulation of the sympathetic nervous system, causing inappropriate vasodilation and resultant hypotension, bradyarrhythmias, and temperature dysregulation. Neurogenic shock is not to be confused with spinal shock.

In the traumatically injured patient, the physical exam may suggest a high-level spinal cord injury. Patients will often present with hypotension and shock as well as bradycardia because of a loss of reflex sympathetic tachycardia. Other signs of spinal cord injury—such as diminished motor and sensory exam, priapism, loss of rectal tone and reflexes—help confirm the diagnosis. It is vitally important that other forms of shock be ruled out first in the trauma patient, because hemorrhage is the number one cause of shock in this patient population.

Basic labs should be obtained, but the core of the workup should be imaging. Spinal x-rays have fallen out of favor, given their very insensitive nature. Computed tomography (CT) or magnetic resonance imaging should be used to confirm the diagnosis.

After ruling out other concomitant forms of shock, fluids and vasopressors may be required to support the patient.

1. The first step in treatment is addressing fluid status and increasing the circulating volume. Infusion of 1 to 2 L of isotonic crystalloid will help with hypotension from the vasodilation and further improve preload.
2. MAP goals >85 mm Hg should be obtained to aid in spinal perfusion, adding a vasopressor if not obtained with fluid resuscitation.
 - Phenylephrine, an α -adrenergic receptor agonist, is the first-line therapy for neurogenic shock without bradycardia. Given its potent α -receptor stimulation, it provides isolated vasoconstriction of the peripheral vasculature.
 - Norepinephrine is a sympathomimetic that increases HR and CO by working both as an α and as a β_1 agonist. This medication is often the first-line therapy if both hypotension and bradycardia are present.

Anaphylactic Shock

Anaphylactic shock is a severe allergic reaction that affects multiple organ systems, but most importantly, the cardiovascular and respiratory systems. Immunoglobulin E binds the source antigen, causing mast cells and basophils to have a massive release of inflammatory mediators such as histamine. It is the massive release of these inflammatory mediators that cause smooth muscle contraction within the bronchi, severe vasodilatation, leaking capillaries, and depressed heart contractility. Given this severe and rapid suppression of normal human physiology, the recognition and diagnosis of anaphylactic shock is critically important.

The majority of anaphylactic reactions are diagnosed clinically. Laboratory tests can help support the diagnosis, including plasma tryptase obtained within the first 3 hours. Plasma histamine levels can also be obtained in the acute exposure within 15 to 20 minutes of presenting symptoms. Lastly, urine histamine metabolites may be detected if checked within an hour of the event.

Treatment is supportive until the offending agent has metabolized and removed from the body and involves ensuring that the offending agent has been halted. Given the concern for significant angioedema associated with anaphylactic shock, there should be a low threshold for intubation. Airway edema should be treated with 125 mg of IV methylprednisolone and redosed as needed. Epinephrine should be injected at a dose of 0.3 to 0.5 mg intramuscularly with repeat dosing every 5 to 15 minutes as needed. If possible, IV epinephrine should be administered and a drip started to maintain a MAP >65 mm Hg. Albuterol nebulizers should be administered to help relieve bronchospasms. Lastly, H₁ and H₂ antihistamines should be administered to effectively block histamine receptors.

Adrenal Crisis

The adrenal glands play a key role in the maintenance of BP through the production of cortisol and aldosterone. These hormones function to enhance the renin–angiotensin system as well as the production of endogenous epinephrine. Insufficient adrenal production can come in three methods:

1. Primary adrenal insufficiency—inability of the adrenal glands to produce adequate levels of hormones, seen in Addison's disease, or adrenal gland removal
2. Secondary adrenal insufficiency—inability of the pituitary gland to provide adequate stimulation of the adrenal gland
3. Tertiary adrenal crisis—insufficient exogenous steroid support

Diagnosis is made clinically as well as through lab tests. Clinically, the patient may experience fatigue, lethargy, abdominal complaints, fever, psychiatric manifestations, and hypotension in all forms of adrenal crisis. Furthermore, electrolyte derangements such as hyponatremia and hyperkalemia may be present. A thorough history should be undertaken as, often, adrenal crisis may be the result of a lack of exogenous steroids as the patient may take them long term. Furthermore, adrenal crisis is usually the result of another pathologic influence, such as septic shock. Clinical hypotension that is refractory to volume replacement and vasopressor therapy is suggestive of adrenal crisis.

Treatment includes volume resuscitation with the addition of dextrose if the serum glucose level is low. If the patient takes chronic steroids for another condition, those should be restarted urgently. If there is concern for adrenal crisis secondary to septic shock, a cosyntropin stimulation test can be performed using 250 µg of

cosyntropin, but the current recommendations from the Surviving Sepsis Campaign state that patients who remain on vasopressor medications or whose vasopressor medication dose is increasing should have a course of hydrocortisone 50 mg every 6 hours started, assuming adrenal crisis is playing a role in the patient deterioration. Furthermore, the infection or other offending pathology should be treated.

OBSTRUCTIVE SHOCK

Obstructive shock refers to impediment to flow of blood in the cardiopulmonary circuit, most commonly due to extracardiac causes, resulting in poor right ventricle output. The etiologies of obstructive shock are divided into two categories: pulmonary vascular and mechanical. Most causes of pulmonary vascular obstructive shock can be attributed to right ventricular failure from a hemodynamically significant pulmonary embolism (PE) or severe pulmonary hypertension (PH). Right ventricular failure occurs because the myocardium is unable to generate enough pressure to overcome the high pulmonary vascular resistance associated with PE or PH. This process can proceed to acute right heart syndrome, resulting in cardiogenic shock.

Mechanical causes of obstructive shock include tension pneumothorax (PTX), pericardial tamponade, constrictive pericarditis, and restrictive cardiomyopathy. Mechanical obstructive shock presents clinically as hypovolemic shock, given the decreased preload from the reduced venous return to the right atrium or inadequate right ventricle filling.

Technically, PH, cardiomyopathies, and constrictive pericarditis cause impediment to the flow of blood in the cardiopulmonary circuit. However, these diseases are typically more progressive and diagnosed prior to the patient developing obstructive shock. PH presents with exertional dyspnea and fatigue, later progressing to overt right ventricular failure with exertional chest pain or syncope and congestion (peripheral edema, ascites, and pleural effusion). PH is diagnosed with imaging, including echocardiography to estimate pulmonary artery pressure, and pulmonary function studies. PH is categorized into groups 1 to 5 on the basis of the etiology of the disease. Initial therapy is directed at the underlying cause of the PH, in addition to the administration of diuretics, oxygen, and anticoagulant therapies. Patients with persistent PH despite treatment of the underlying cause should be treated with advanced therapies according to the functional class of the World Health Organization.

Cardiomyopathies cause an impaired contraction of one or both ventricles, resulting in impaired systolic function, and may progress to overt heart failure. Patients present with atrial and/or ventricular arrhythmias, and sudden death can occur at any stage in the disease. Signs and symptoms are those consistent with heart failure (whether systolic or diastolic). Treatment is aimed at the underlying disease and the effects of heart failure.

Myocarditis refers to inflammation of the heart muscle. Patients present with varying symptoms ranging from no symptoms and changes on electrocardiogram to fulminant heart failure. Diagnosis is suspected on clinical examination and confirmed by histopathologic criteria on endomyocardial biopsy. Treatment depends on the etiology of the myocarditis and includes both specific therapies focused on the cause and nonspecific therapy aimed at the clinical manifestations, such as heart failure and arrhythmias.

Acute tamponade occurs most commonly secondary to trauma, insertion of a central venous catheter, or a thoracic procedure, and can develop with relatively small volumes of pericardial fluid. Tamponade that

develops less acutely is more likely to demonstrate distended neck veins, muffled heart sounds, and an increased paradoxical pulse (>15 mm Hg). It is important to distinguish this etiology of hypoperfusion from congestive heart failure (CHF) or cardiogenic shock because reducing fluid intake and administering a diuretic would reduce venous return further in tamponade. CHF usually results in normal or elevated BP, whereas tamponade results in hypotension. Therefore, tamponade simulates cardiogenic shock more closely than CHF. Because cardiogenic shock requires a major insult to myocardial function, hypotension with elevated CVP should increase a suspicion of tamponade or a tension PTX unless obvious evidence of severe myocardial malfunction is found.

Diagnosing tension PTX or pericardial tamponade is based primarily on clinical suspicion and physical findings. If life-threatening obstructive shock is present, further workup should not be pursued and the cause treated immediately, to avoid cardiopulmonary collapse and death. If the condition permits, imaging such as chest x-ray, CT chest, or echocardiogram can assist with the diagnosis of obstructive shock. Thoracic imaging in tension PTX may show a white visceral pleural line that is separated from the parietal pleura by a collection of gas, no pulmonary vessels visible beyond the visceral pleural line, with or without collapsed lung, shift of mediastinum to contralateral side, and depression of hemidiaphragm.

With symptomatic tension PTX, treatment consists of emergently releasing the tension (needle decompression), followed by closed thoracostomy. Removal of the fluid surrounding the heart (pericardiocentesis/pericardial window/repair of a cardiac wound) is the most effective therapy, and it can result in a dramatic improvement in CO. However, venous return also improves as a result of increasing intravascular volume with IV fluid. Therefore, vigorous fluid administration should be provided despite an elevated CVP.

CARDIOGENIC SHOCK

Cardiogenic shock is defined as sudden failure directly involving the heart “pump” itself. This results in an inability of the heart to adequately supply blood to the end-organ systems of the body, creating a lack of oxygen delivery to tissues and therefore a shock state. Cardiac index (CI) is used to assess for cardiogenic shock, where $CI = CO/TBSA$, where TBSA is total body surface area (normal, $2.5\text{--}4$ L/min/m²; cardiogenic shock, ≤ 2.2 L/min/m²).

Although the most common form of cardiogenic shock is caused by a myocardial infarction (MI), other cardiac pathology may also result in cardiogenic shock and include cardiac arrhythmias, cardiomyopathy, heart valve problems, ventricular outflow obstruction such as with aortic valve stenosis or aortic dissection, and ventriculoseptal defects. Early recognition and diagnosis of cardiogenic shock is imperative, because it can be rapidly fatal if not treated in a timely manner.

Diagnosis starts with a thorough bedside history and physical. A high suspicion must be maintained in high-risk patients. Patients with a classic MI presentation will present with crushing substernal chest, upper extremity, back, epigastric, or jaw pain; however, females or patients with neuropathic changes in innervation to the heart (i.e., diabetic patients or heart transplant patients) may present with atypical pain or nausea. A valvular cause may result in the auscultation of a new murmur. If the patient has developed left heart failure, it can result in pulmonary congestion, causing shortness of breath, hypoxemia, and tachypnea. In right heart

failure, systemic congestion may cause jugular venous distention. Diagnostic modalities include the following:

- Electrocardiogram: new ST changes, new Q waves, or a new left bundle branch block suggest myocardial ischemic changes. The universal definition of ST-elevation myocardial infarction (STEMI) requires new ST elevation in at least two contiguous leads of ≥ 2 mm (0.2 mV) in men or ≥ 1.5 mm (0.15 mV) in women in leads V2–V3 and/or of ≥ 1 mm (0.1 mV) in other contiguous chest leads or the limb leads. Patients can also have an MI without changes in the ST segment.
- Lab values: troponin, arterial blood gas, lactate, complete blood count, and basic metabolic panel.
- Transthoracic and/or transesophageal echocardiogram: depressed ejection fraction, valvular defects, cardiac wall motion abnormalities, and other potential mechanical cardiac defects.
- Chest x-ray may be helpful in determining pulmonary congestion from heart failure.

The treatment of cardiogenic shock begins with the establishment of good IV access. This may require a central line or Swan-Ganz catheter to provide continuous monitoring of heart function. The optimization of IV volume status will help optimize heart function. This is especially important in patients who are suffering from right heart failure related to a traumatic event. Oxygenation supplementation, intubation, and ventilator support may be needed. Medication administration includes the following:

- Aspirin 325 mg: given if patient is experiencing an MI
- Nitroglycerin: should be given to help improve perfusion to the coronary arteries as long as BP can tolerate it
- Heparin infusion: given if patient is experiencing an MI
- Norepinephrine or dopamine: to maintain a MAP ≥ 65 mm Hg
- Dobutamine or milrinone: to help improve cardiac contractility. These inotropic agents can cause further hypotension, given their afterload reduction properties, so additional vasopressor medication may be required.

Percutaneous coronary intervention (PCI) is the mainstay of therapy for MI and should be completed within 120 minutes of the onset of symptoms for STEMI and all patients with cardiogenic shock, regardless of the time of onset. If PCI cannot be completed within 120 minutes, fibrinolytic therapy should be initiated in the absence of contraindications. Strong consideration should be considered for patient transfer to a PCI center. Coronary artery bypass grafting is indicated in patients with STEMI and coronary anatomy not amenable to PCI who have ongoing or recurrent ischemia, cardiogenic shock, severe heart failure, or other high-risk features or mechanical defects.

Other forms of mechanical support include the insertion of an intra-aortic balloon pump. This device is used mainly for left ventricular failure and is placed in the proximal descending aorta usually through the femoral artery. When the heart is in systole, the pump is deflated to improve afterload reduction and offloading from the heart. When the heart is in diastole, the pump is inflated to better perfuse the coronary arteries.

Ventricular assist devices (VADs) are surgically inserted into one ventricle, or both, to help provide additional circulatory support from a failing heart. In worst-case scenarios, if cardiac function cannot recover

enough to support circulation on its own, the VAD would be required as a surrogate prior to heart transplantation.

SUMMARY

Shock, or “a rude unhinging of the machinery of life,” refers to a state of cellular and tissue hypoxia caused by reduced oxygen delivery and/or increased oxygen consumption or inadequate oxygen utilization. The effects of hypoxia on body cellular metabolism are initially reversible but can rapidly become irreversible, resulting in MOF and death. There are four main types of shock: hypovolemic, distributive, obstructive, and cardiogenic. Each presents with identifying signs and symptoms and physiological parameters. Laboratory studies and imaging exist to assist with diagnosis. Recognizing shock and restoring circulation are the primary tenets for managing the patient with shock. Without timely treatment, shock can lead to irreversible organ damage, MOF, and death.

SUGGESTED READINGS

Holcomb J, Tilley B, Baraniuk S. Transfusion of plasma, platelets, and red blood cells in a 1:1:1 vs a 1:1:2 ratio and mortality in patients with severe trauma: the PROPPR randomized clinical trial. *JAMA*. 2015;313(5):471–482.

Singer M, Deutschman CS, Seymour CW, et al. The Third International Consensus Definitions for Sepsis and Septic Shock (Sepsis-3). *JAMA*. 2016;315:801–810.

Welsford M, Nikolaou NI, Baygui F. Part 5: acute coronary syndromes. 2015 International Consensus on Cardiopulmonary Resuscitation and Emergency Cardiovascular Care Science with Treatment Recommendations. *Circulation*. 2015;132:S146–S176.

Sample Questions

Questions

Choose the best answer for each question.

- Shock is best described as
 - a state of hypotension.
 - a state of low CO.
 - a state of low vascular resistance.
 - a state of cellular and tissue hypoxia.
 - a state of profound depression of the vital processes.
- The major determinants of ventricular performance are
 - CVP, systemic vascular resistance, and CO.
 - preload, afterload, and contractility.
 - wedge pressure, systemic vascular resistance, and pulmonary vascular resistance.
 - CVP, MAP, and HR.

- E. wedge pressure, MAP, and pulmonary vascular resistance.
3. The first step in the management of hypovolemic shock is
- A. determining the cause.
 - B. vasopressors to increase BP.
 - C. inotropes to increase HR.
 - D. rapid fluid replacement to restore preload.
 - E. rapid intubation for respiratory support.
4. The most common cause of shock in surgical patients is decreased venous return. What clinical conditions cause decreased venous return?
- A. Peritonitis
 - B. Tension PTX
 - C. Pericardial tamponade
 - D. Massive bleeding
 - E. All the above
5. Which of the following is true?
- A. A 10% loss of blood volume results in tachycardia but not hypotension.
 - B. A 20% loss of blood volume results in tachycardia and hypotension.
 - C. A 35% loss of blood volume results in tachycardia but not hypotension.
 - D. A hypovolemic patient's vital signs and physical findings show evidence of hypoperfusion roughly in proportion to the amount of volume deficit.
 - E. Agitation, tachypnea, and peripheral vasoconstriction are seen only in patients with hypovolemic shock.

Answers and Explanations

1. Answer: D

Although all of these are true to some extent, the most accurate answer is D. For more information on this topic, please see the introductory section at the beginning of this chapter.

2. Answer: B

CVP and wedge pressure are indirect indicators of preload. Systemic vascular resistance, pulmonary vascular resistance, and MAP are indicators of afterload. HR affects CO and indirectly affects contractility. The best answer is B, because these are the major determinants of ventricular performance. For more information on this topic, please see the section on Pathophysiology.

3. Answer: D

Although determining the cause of hypovolemic shock is important for determining what needs to be done later, restoring volume should be started first. Vasopressors may reduce tissue perfusion, and inotropes are usually unnecessary and possibly harmful because patients are already tachycardic. For more

information on this topic, please see the section on Hypovolemic Shock.

4. Answer: E

The most obvious answer is massive bleeding. However, increased pressure in the chest with tension PTX or pericardial tamponade or decreased venous volume due to third spacing from peritonitis can also cause decreased venous return. For more information on this topic, please see the sections on Hypovolemic Shock and Obstructive Shock.

5. Answer: D

A 10% blood volume loss does not produce changes in vital signs. A 20% loss will cause tachycardia but not hypotension. A 30% loss will cause tachycardia and hypotension. Agitation, tachypnea, and vasoconstriction are seen with any etiology of hypoperfusion. For more information on this topic, please see the section on Hypovolemic Shock.

Surgical Critical Care

Melissa E. Brunsvold, Brian J. Daley, and Nicole A. Stassen

Surgical critical care involves treating very complex physiologic derangement to maximize outcomes. Hypovolemia, or most directly, hypoperfusion, from either blood loss or maldistribution, is the hallmark of surgical critical illness. The surgical intensive care unit (SICU) of the 21st century integrates sophisticated technologies along with a cooperative multidisciplinary team. Patients in the intensive care unit (ICU) have dysfunction of one or more of the body's organ systems, or the potential to develop such dysfunction. The SICU team includes respiratory therapists; pharmacists; physical, occupational, and speech therapists; dietitians; and social workers. Systematic programs for care, or protocols, are developed for particular facets of care, such as ventilator weaning, burn care, and so on. Many protocols are published on the basis of literature evidence or expert consensus guidelines that link care delivered to outcome. The goal is for the patient to receive the right therapy at the right time.

RESPIRATORY FAILURE

Prevention and Respiratory Monitoring

Tachypnea is the best predictor of critical illness. Preventing respiratory failure must begin in the preoperative phase in elective cases and immediately in emergent cases. Inadequate postoperative or posttrauma pain control can result in poor respiratory effort. Secretions are not cleared adequately, and pneumonia may result. Pain control modes such as epidurals, nerve blockades, and nonnarcotic analgesics are used. Narcotics (either intravenous or oral) are worrisome, because they may produce respiratory depression, especially in the elderly.

Oxygen saturation is monitored by continuous pulse oximetry, allowing titration of supplemental oxygen. Carbon dioxide levels are monitored by sensors in the breathing circuit or by arterial blood gases.

Interventions

Respiratory failure occurs from hypoxia (low partial pressure of oxygen [PaO_2]), hypoventilation (high partial pressure of carbon dioxide [PCO_2]), or both. It is important to determine the cause to initiate the correct treatment. Treatment for hypoxic respiratory failure involves increasing oxygen available for transport into the pulmonary circulation (increased oxygen concentrations and mean airway pressures), and treatment for hypercarbic failure involves increasing minute ventilation. The first intervention is to administer high-flow oxygen. If oxygen alone is ineffective, then positive pressure ventilation may help.

Noninvasive positive pressure ventilation can be provided via a tightly fitting face mask as continuous positive airway pressure (CPAP) or bilevel positive airway pressure (BiPAP), which provides separate pressures for inspiration and expiration. These modalities work best with quickly reversible causes of respiratory failure (e.g., fluid overload).

If these methods are not effective, invasive positive pressure ventilation is required. Tracheal intubation with a cuffed tube allows the delivery of high concentrations of oxygen and positive pressure ventilation. Indications for intubation include inadequate oxygenation, inadequate ventilation, increased work of breathing, and inability to protect the airway from aspiration.

Mechanical Ventilation

Ventilation modes are categorized as volume controlled (VC) or pressure controlled (PC). In VC, the ventilator provides a tidal volume regardless of the airway pressure generated. VC modes are further categorized as assist control (AC) and intermittent mandatory ventilation (IMV). In AC, all breaths, whether initiated by the ventilator or by the patient, provide the set tidal volume. In IMV, machine tidal volumes are given at set rate. Additional pressure support is given for spontaneous breaths and can be used either as a stand-alone or as a supplement to IMV. Additional pressure in the ventilator circuit at the end of expiration, called positive end-expiratory pressure (PEEP), helps to prevent alveolar collapse and maintains those alveoli as functional parts of the lung in oxygenation and ventilation.

Barotrauma is a repetitive injury to the lungs that results in continued inflammation, pneumothorax, and impaired ventilation and tends to occur more frequently with VC modes. PC modes deliver flow to a set inspiratory pressure allowing for a decreased incidence of barotrauma with these modes. Pressure support ventilation (PSV) is one type of PC ventilation that is based on inspiratory demand and flow decreasing to a certain level. Since the patient controls the respiratory rate and receives support rapidly, patients may find this mode more comfortable than VC ventilation. Airway pressure is set by the clinician. The tidal volume provided to the patient is variable and is determined by the resistance of the alveoli or lung compliance.

In severe hypoxemia, inversing the inspiratory:expiratory (I:E) ratio can help recruit alveoli and improve oxygenation. In normal spontaneous breathing, the expiratory time is about twice as long as the inspiratory time (an I:E ratio of 1:2). An I:E ratio of 1:1.5 to 1:4 is normal for an adult on mechanical ventilation. A ratio is termed inverse when the I:E ratio is 2:1 or higher. The extension of the inspiratory in comparison with the expiratory time leads to an increased mean airway pressure and potentially to improved oxygenation. Adult respiratory distress syndrome (ARDS) is a result of global inflammation from infection, trauma, or other insult, resulting in changes in the alveoli, which impairs oxygenation and ventilation. The lung-protective ventilatory strategy uses tidal volumes of 6 to 8 mL/kg to prevent barotrauma. Combinations of PEEP and fraction of inspired oxygen (FiO_2) are adjusted to maintain adequate PaO_2 .

Weaning

The initial issue in determining whether to wean a patient from the ventilator is to assess readiness to wean; all acute issues must be resolved. FiO_2 must be titrated down and PEEP must be low. A daily trial of spontaneous breathing on minimal support (pressure support of 5 cm H_2O) is effective. If the patient tolerates the trial with an adequate respiratory rate, tidal volume, and oxygen saturation, the patient can be extubated.

This rapid shallow breathing index (frequency/tidal volume in liters) is a vetted method of predicting successful extubation.

CARDIOVASCULAR FAILURE

Hemodynamic Monitoring

Arterial Catheterization

Arterial catheterization allows continuous measurement of blood pressure (BP) and arterial blood collection for laboratory studies. Complications of arterial catheterization are rare but include infection, bleeding, vascular injury (pseudoaneurysm and arteriovenous fistula), distal ischemia, and thromboembolism. BP readings must be carefully assessed, because malpositioning of the transducer or dampening of the waveform by air bubbles or excessive length gives incorrect values. BP can be overestimated if the system is incorrectly calibrated.

Central Venous Catheterization

Central venous catheters (CVCs) are common in critically ill patients (Figure 6-1) . Indications for central venous catheterization include hemodynamic monitoring of central venous pressure (CVP) readings, administration of medications that may be irritating to peripheral vessels, and inability to obtain peripheral access. Special CVCs, often called “introducers,” are used for large-volume resuscitation. Complications of CVCs include pneumothorax, malpositioning, infection, thrombosis, vascular injury, air embolism, and arrhythmia. Confirmation of placement in the desired location is necessary before infusing potent agents. A CVC should be removed when the need for central access is over.

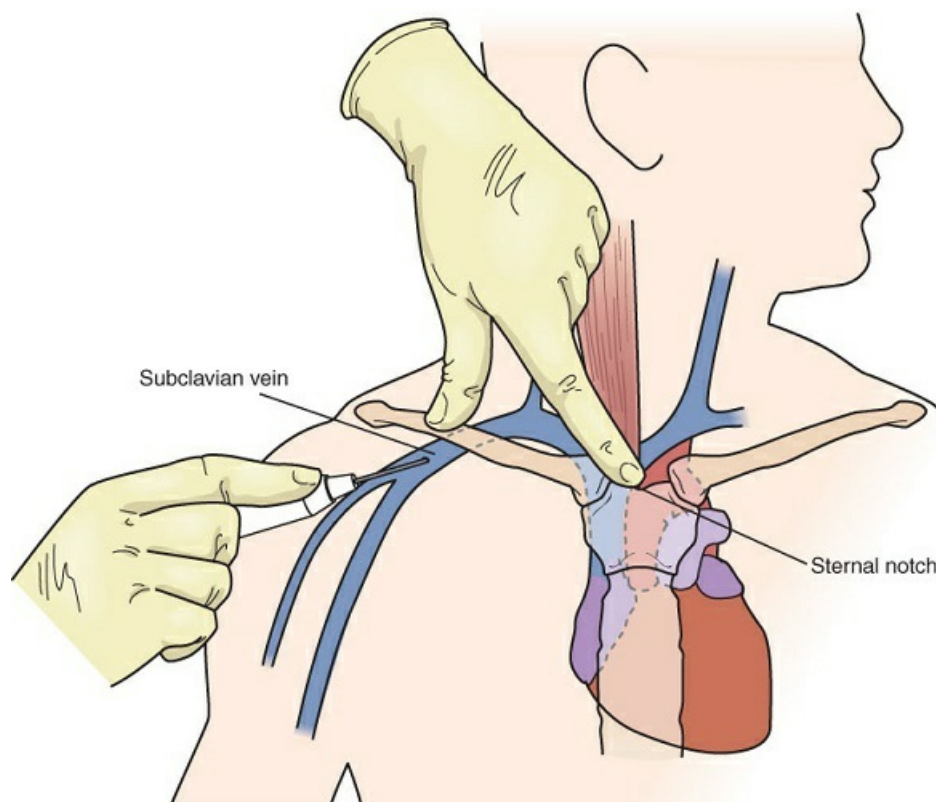

Figure 6-1 Central venous catheterization is often accomplished via the subclavian vein. Understanding the anatomic relationships between the clavicle, subclavian vein, and the underlying pleura is important for safe cannulation.

Other Methods of Hemodynamic Monitoring

Less invasive methods of hemodynamic monitoring can be used. Increased pulse pressure variability during mechanical ventilation can be a simple method for identifying hypovolemia. Very narrow pulse pressures suggest poor stroke volume, as in profound hypovolemia or cardiac dysfunction. Echocardiography can provide evidence of cardiac dysfunction or pericardial fluid, as well as an estimation of volume status. Esophageal Doppler monitoring uses flow to estimate stroke volume. Many practitioners follow base deficit or lactate levels to gauge both adequate volume and cardiac function.

Hemodynamic Support

Inotropes

In cardiac failure, sepsis-induced myocardial dysfunction, or cardiogenic shock, the contractile function of the myocardium is depressed. Inotropic support with agents such as norepinephrine, dobutamine, epinephrine, and phosphodiesterase inhibitors supports cardiac function and oxygen delivery. Vasopressors, which increase vascular tone, may also be needed.

Epinephrine is a potent naturally secreted adrenal hormone that has marked effects on contractility and increasing vascular tone. A precursor of epinephrine, norepinephrine is the agent of choice in sepsis. Both agents increase myocardial oxygen consumption and decrease visceral blood flow. Dobutamine increases myocardial contractility and heart rate. Again, myocardial oxygen consumption is increased, and may worsen cardiac function. Because peripheral vasodilatation can occur, dobutamine may not be the best inotrope in a hypotensive patient. Dobutamine may lead to tachyarrhythmias, which also affect cardiac output. Phosphodiesterase inhibitors increase myocardial contractility coupled with myocardial and vascular smooth muscle relaxation. These agents may exacerbate hypotension and tachyarrhythmias, but less so than dobutamine.

Vasopressors

Norepinephrine is a potent vasoconstrictor, making it a first-line agent for distributive shock, such as sepsis. Phenylephrine can be effective in patients with vasodilatory shock, but it can decrease stroke volume by increased afterload. Vasopressin, a pituitary hormone regulating volume status, has positive effects in refractory septic shock by stimulating vasopressin receptors, bypassing catecholamine receptors, and increasing sensitivity to catecholamines.

Cardiogenic Shock

Cardiogenic shock is caused by decreased cardiac function from myocardial infarction, sepsis, trauma, or medications. Dysrhythmias may also contribute to poor cardiac function and shock. For example, tachycardia affects cardiac output by reducing filling time and stroke volume. Bradycardia reduces cardiac output directly. Valvular dysfunction may lead to cardiogenic shock. Echocardiography is helpful in defining the cause and

directing therapy. First-line treatment involves optimization of volume status and inotropes. Mechanical circulatory support, such as the intra-aortic balloon pump (Figure 6-2), may be beneficial if this is the case. Newer ventricular devices are also available (left ventricular assist device [LVAD], Impella).

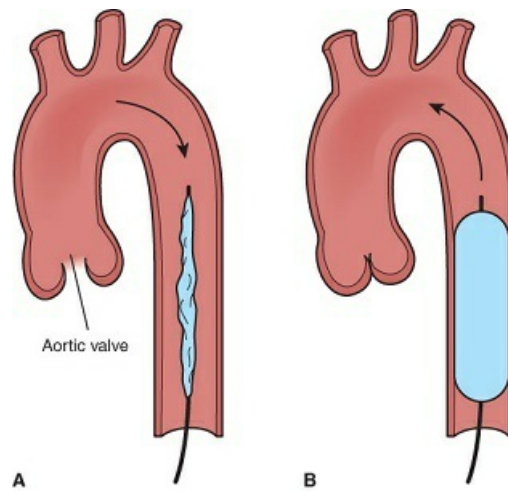

Figure 6-2 A, The intra-aortic balloon pump is placed via the femoral artery into the proximal, descending aorta. B, The balloon is inflated during diastole increase coronary and cerebral perfusion and is then deflated just before systole to decrease afterload.

A general approach to the patient in shock is presented in Figure 6-3.

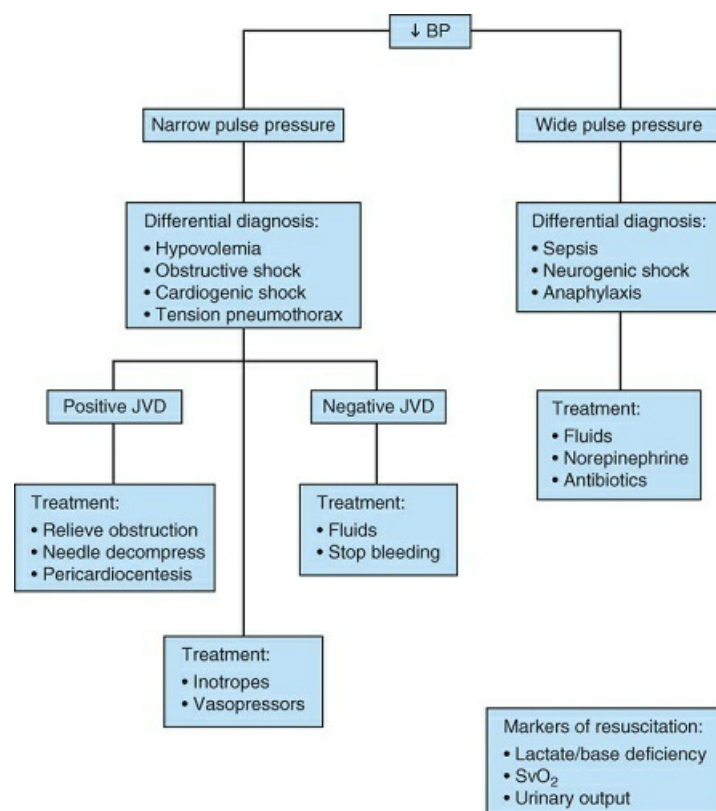

Figure 6-3 Bedside shock diagnosis and treatment. BP, blood pressure; JVD, jugular venous distension; SvO₂, mixed venous oxygen saturation.

Cardiac Arrest

With sudden cardiac arrest in the ICU, acute myocardial infarction, pulmonary embolism (PE), acute respiratory decompensation (aspiration or mucous plugging), tension pneumothorax, or massive hemorrhage must be considered. First-line treatment for any cardiac arrest not caused by blood loss is the initiation of cardiopulmonary resuscitation (CPR; the 2015 Advanced Cardiovascular Life Support [ACLS] Guidelines). Asystole and pulseless electrical activity (PEA) are frequently caused by reversible factors: hypovolemia, hypoxia, hydrogen ions (acidosis), hypo- or hyperkalemia, hypoglycemia, hypothermia, toxins, tamponade (cardiac), tension pneumothorax, and thrombosis (coronary or pulmonary).

ACUTE KIDNEY INJURY

Acute kidney injury (AKI) occurs in 5% to 10% of hospitalized patients. The criteria for the diagnosis have been defined by global consensus (Kidney Disease Improving Global Outcomes [KDIGO]) based on serum creatinine levels (Table 6-1). AKI results in retention of nitrogenous waste; fluid, electrolyte, and acid–base imbalance; and alters the effects of the many medications excreted through the kidneys. AKI is associated with a significant increase in morbidity and a mortality rate of 150% to 300%, depending on severity. Although the kidney is unique in its ability to regulate its own blood flow, the critically ill patient is at risk for hypoperfusion resulting from hemorrhage, hypovolemia, cardiac pump failure, and use of medications that cause vasoconstriction. Nephrotoxic agents such as intravenous contrast, antibiotics, and antifungal agents are common in the ICU.

TABLE 6-1 Staging of Acute Kidney Injury

Stage	Serum Creatinine	Urine Output
1	1.5–1.9 × baseline or > 0.3 mg/dL increase	<0.5 mL/kg/hr for 6–12 hr
2	2.0–2.9 × baseline	<0.5 mL/kg/hr for >12 hr
3	3 × baseline or >4 mg/dL or RRT or GFR < 35 mL/min in patients < 18 y	Anuria < 12 hr

GFR, glomerular filtration rate; RRT, renal replacement therapy.

From Kidney International. KDIGO clinical practice guidelines 2012. <http://www.kidney-international.org>. Accessed July 7, 2018.

Reprinted from Woo KT, Chan CM. KDIGO clinical practice guidelines for bisphosphonate treatment in chronic kidney disease. *Kidney Int.* 2011;80(5):553–554. Copyright © 2011 International Society of Nephrology. With permission.

Renal Monitoring

Primary preventative strategies include ensuring adequate volume status, maintaining perfusion pressure by keeping the mean arterial pressure >60 mm Hg, and limiting exposure to potentially nephrotoxic agents. Early identification of renal dysfunction allows earlier treatment and results in an improved outcome. Urine output is an indicator of systemic perfusion and is easy to monitor. An adult should make at least 0.5 mL/kg/hour and children 1 mL/kg/hour. Production of urine in amounts less than this should prompt immediate investigation. There are limitations to using urine output as a monitor of systemic perfusion and a measure of renal function. It is possible to have high-output renal failure, in which the kidney produces large volumes of

urine but is not reabsorbing electrolytes or excreting nitrogenous waste products. The other markers for inadequate perfusion, lactate and base deficit, remain the best measures. Serum creatinine levels measure renal function serially in the critical care setting.

$$\text{Creatine clearance (mL/min)} = \frac{[\text{urine Cr (mg/dL)} \times \text{Volume (mL/24 hr)}]}{[\text{Serum Cr (mg/dL)} \times 1,440 (\text{min/24 hr})]}$$

Measuring the concentrating ability distinguishes oliguria caused by prerenal factors, such as hypovolemia, from that caused by impaired tubular function. Sodium and water reabsorption is compromised in cases of intrinsic renal failure but not in prerenal azotemia. The fractional excretion of sodium distinguishes prerenal from renal causes of azotemia. The fractional excretion of sodium (FENa) is calculated as

$$\text{FENa} = \frac{[(\text{Urine Na} \times \text{Serum Cr})]}{(\text{Urine Cr} \times \text{Serum Na})} \times 100$$

In normal individuals, the FENa is <1% to 2%. In an oliguric patient, a value of <1% suggests a prerenal cause. A value of >2% to 3% suggests compromised tubular function.

In the SICU, blood urea nitrogen (BUN) is of limited value, because it is affected by the production of nitrogenous wastes, from high-protein diets, reabsorption of hematomas, and blood from the gastrointestinal (GI) tract.

Management of Acute Kidney Injury

The first step for managing any patient with AKI is to acquire a relevant history, including baseline state of health, baseline laboratory values, hypotension status, and recent exposure to known nephrotoxins. The clinician should then calculate the FENa. Postrenal failure is determined by placement or flushing of a urinary catheter. Ultrasound imaging can rule out bilateral obstruction of the ureters. The most common type of AKI in the SICU is acute tubular necrosis secondary to ischemia. Once the cause of AKI is determined, renal perfusion is optimized with appropriate volume and cautious use of vasoactive agents. An all too common mistake in surgical patients is to assume that the prerenal etiology is solely lack of volume. Although this is a very common cause, decreased cardiac output is also frequent and may require inotropic or vasopressor support. Dopamine at low doses increases sodium excretion, thus increasing urine output, but large clinical trials have demonstrated no improvement in AKI. Ensuring adequate oxygenation is also important when resuscitating the injured kidney.

Because of the kidney's role in eliminating many medications, the doses of many medications need to be adjusted ("renal dosing"), and some medications need to be discontinued. Medications known for their nephrotoxicity should be avoided.

Renal dysfunction can lead to platelet dysfunction and an increased risk of bleeding.

Renal Replacement Therapy

Indications for renal replacement therapy (RRT) are volume overload, electrolyte disturbances (hyperkalemia), metabolic acidosis, and severe azotemia. All forms of RRT (also commonly known as dialysis) rely on the principle of allowing water and solute transport through a semipermeable membrane. Ultrafiltration achieves

volume removal by using a pressure gradient to drive water across the membrane. RRT is classified as intermittent or continuous. An example of intermittent RRT is hemodialysis, which allows rapid removal of solute and volume and rapid correction of electrolytes and acidosis. Its disadvantage is hypotension. Continuous RRT is gradual; therefore, volume removal, azotemia, electrolyte balance, and acid–base status may be better managed.

RRT requires large-bore venous access (Figure 6-4). Acutely, nontunneled and noncuffed CVCs can be used. Typically, these are placed in the internal jugular or femoral veins, sparing the subclavian veins to prevent strictures and thrombosis that would complicate long-term access. For long-term access, tunneled and cuffed dialysis catheters can be placed to decrease risk of infection. Alternatively, an arteriovenous fistula can be surgically created directly between the vessels or using graft material, such as polytetrafluoroethylene.

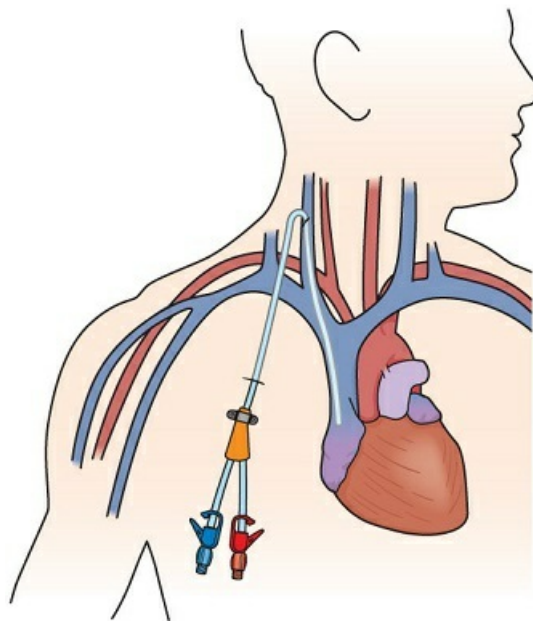

Figure 6-4 Patients with chronic renal failure require long-term venous access for dialysis. A dialysis catheter with an adherent antibiotic- or silver-impregnated cuff can be tunneled under the skin.

A general approach to the patient with acute renal failure is illustrated in Figure 6-5.

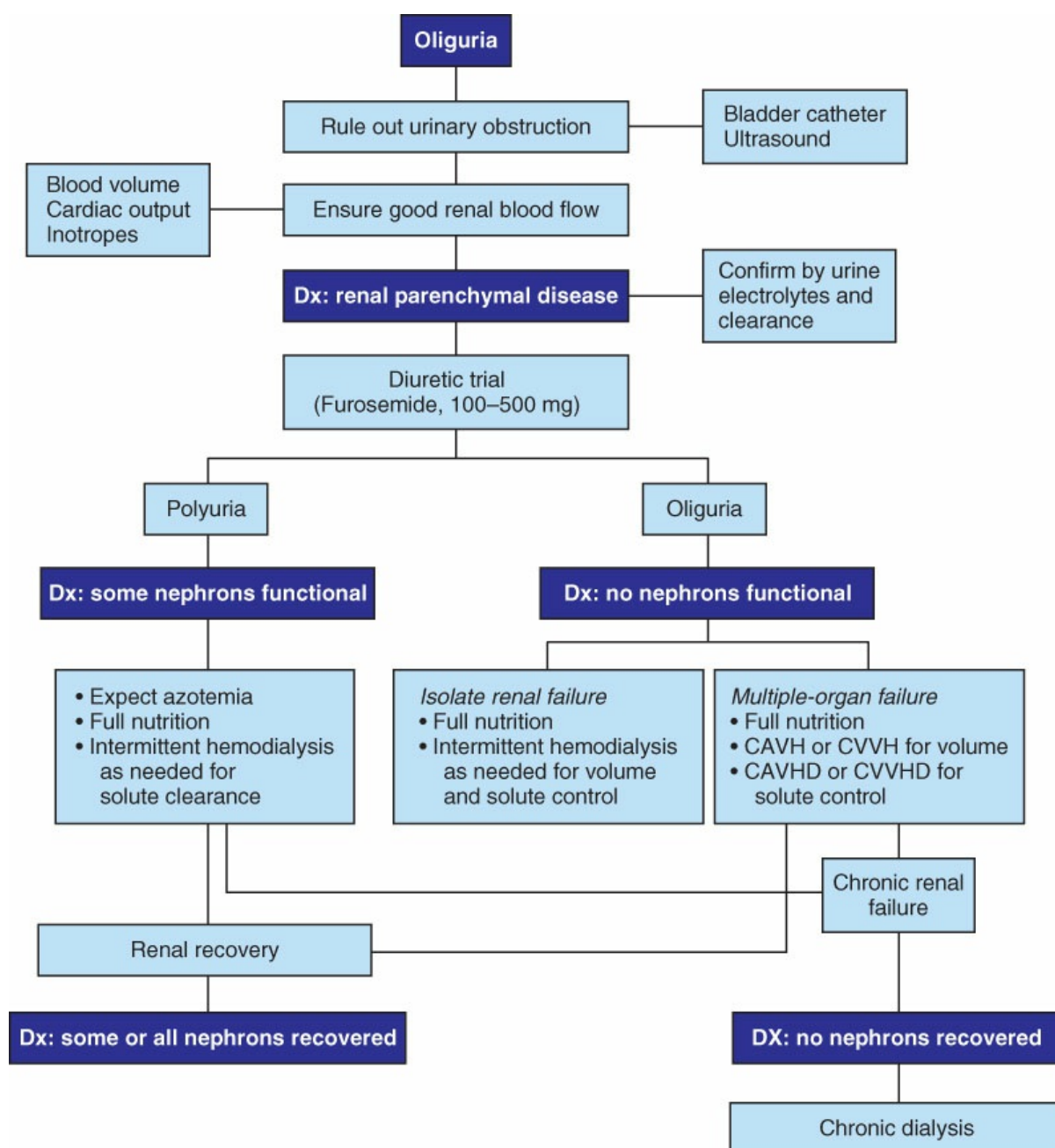

Figure 6-5 Workup and management of acute renal failure. CAVH, continuous arteriovenous hemofiltration; CAVHD, continuous arteriovenous hemodiafiltration; CVVH, continuous venovenous hemofiltration; CVVHD, continuous venovenous hemodiafiltration; Dx, diagnosis. (Reprinted with permission from Mulholland MW, Lillemoe KD, Doherty GM, et al, eds. *Greenfield's Surgery*. 4th ed. Philadelphia, PA: Lippincott Williams & Wilkins; 2006:208.)

LIVER FAILURE

Complications of chronic liver failure that may result in ICU admission include variceal hemorrhage, encephalopathy, spontaneous bacterial peritonitis (SBP), and hepatorenal syndrome. In addition, liver disease may be a comorbidity of patients presenting with another disease process. Global hypoperfusion can also create liver dysfunction. See Chapter 20 for diagnosis and treatment options.

GASTROINTESTINAL FUNCTION

Normal GI tract function is expected in the SICU. Vomiting, diarrhea, and constipation are common and may be the result of illness, injury, drugs, immobility, or a combination of factors. Simple measures, including elevating the head of the bed and assuring frequent laxation, prevent intolerance.

Gastrointestinal Integrity

Changes in the gut anatomy fall into two major areas—loss of mucosal integrity or ischemia. Gastric erosion, often called stress-related mucosal disease (SRMD), thought to be due to reduced mucosal perfusion, can lead to gastritis or ulceration. Improved hemodynamic resuscitation has reduced gastric ulceration, but there are subsets of SICU patients who require acid prophylaxis (upper GI bleeding, prolonged ventilation [>48 hours], and coagulopathy). Prophylaxis for SRMD involves H_2 antagonists, proton pump inhibitors, or cytoprotective agents. Enteral feeding promotes increased blood flow and reduces intraluminal pH. The colon can also ulcerate or blister from the toxin produced by *Clostridium difficile*.

Ischemia to the gut can occur from obstruction of splanchnic blood flow to the vessels from embolism, or from hypotension or vasoactive agents. Ischemia is marked by abdominal pain and a lactic acidosis, but, early on, tenderness and peritoneal signs may be absent. Ischemia may also result from nonocclusive mesenteric ischemia (NOMI) with global inadequate perfusion. Treatment requires improved hemodynamics.

Abdominal Compartment Syndrome

Abdominal compartment syndrome is a result of elevated intraperitoneal pressures that affect extraperitoneal organ systems. Intraperitoneal pressures, measured via the bladder, >25 cm H_2O indicate abdominal hypertension and are common in obese patients or in postresuscitation states. Abdominal compartment syndrome manifests as impaired pulmonary function, urinary output/renal function, and venous return, leading to hypotension. Early recognition is critical; treatment is decompression of the peritoneal cavity by paracentesis, intraluminal decompression, muscle paralysis, or opening the fascia surgically.

ENDOCRINE DYSFUNCTION

Critical illness can cause profound alterations of the endocrine system. The endocrine system is responsible for the physiologic responses to trauma and stress. As a result, patients with preexisting endocrine disease or those with unrecognized endocrine abnormalities are difficult to manage and have an increased rate of complications and mortality.

Adrenal

In the general population, the incidence of adrenal insufficiency is $<0.1\%$, but it may be as high as 28% in critically ill patients. It also potentiates the vasoconstrictor actions of both endogenous and exogenous catecholamines.

Critically ill patients are at risk for the development of adrenal insufficiency of critical illness (AICI). These patients present with hypotension, unresponsiveness to catecholamine infusions, and/or ventilator dependence. Electrolyte abnormalities (hyponatremia, hyperkalemia) and hypoglycemia may also be present

and not recognized as adrenal insufficiency. Random serum cortisol levels that are <20 µg/dL may be sufficient to diagnose AICI. If the patient is in refractory shock, the Surviving Sepsis Guidelines of 2016 weakly support empiric treatment with steroids.

Glucose Disorders

Hyperglycemia occurs in many critically ill and injured patients and is due to increased sympathetic and adrenal activity and activation of the cytokine cascade. Certain medications such as β-blockers, catecholamines, total parenteral nutrition, and glucocorticoids promote hyperglycemia. Hyperglycemia also stems from decreased insulin release and peripheral insulin resistance.

Hyperglycemia is associated with an increased risk of in-hospital mortality. Tight control of the blood glucose improves outcomes in critically ill and injured patients. Glucose control that is too strict may be more dangerous because of hypoglycemia, so the proper range of appropriate blood glucose levels for specific subgroups of intensive care patients is needed and should be evidence based.

Thyroid Disorders

Critical illness may alter production of thyroid hormone through regulatory changes in thyroid-stimulating hormone (TSH), peripheral metabolism, or alteration in binding proteins. Thyroid storm is severe hyperthyroidism precipitated by surgery, trauma, childbirth, and critical illness. The symptoms are high fever (105°F to 106°F), high-output cardiac failure, and mental status changes. The diagnosis is based on a nondetectable TSH and elevation of T3 (triiodothyronine) and T4 (thyroxine) levels. Decreasing production and release of T3 and T4, blocking their peripheral actions, and addressing the primary cause are the mainstays of treatment.

Hypothyroidism is also common in the SICU. Although rare, myxedema coma is the most severe, with mortality rates of more than 60%. Clinical features include reduced metabolic rate, hypothermia, ileus, bradycardia, decreased cardiac contractility, hypotension, and hypoventilation. An elevated TSH, low T4, hyponatremia, and low glucose are identified. Treatment is external warming, infusing of glucose, and thyroxine replacement. An isolated decrease in T3 with normal TSH is called euthyroid sick syndrome. Currently, replacement therapy is not recommended.

NEUROLOGIC DYSFUNCTION

Sedation/Analgesia

SICU patients frequently require analgesia and/or sedation, particularly during mechanical ventilation. Guidelines from the Society of Critical Care Medicine outline tools for assessing a patient's level of pain and delirium (PAD guidelines). Excessive dosing of medications for analgesia and sedation can cause prolonged time on the ventilator or in the SICU. For pain, a narcotic infusion is usually used. Adjuvants, such as nonsteroidal anti-inflammatory drugs (NSAIDs) or regional anesthesia, can decrease the need for narcotics.

Sedation with short-acting medications is preferred. The goal is to have a calm but responsive patient. Deeper levels of sedation may be required in some circumstances, such as high airway pressures or intracranial hypertension, or during a procedure. To decrease the danger of these medications, which can lead to delayed

awakening, longer days of mechanical ventilation, and prolonged SICU stay, a daily interruption of sedation has become a standard practice.

Delirium

Delirium is acute or fluctuating mental status and inattention, plus disordered thinking or altered level of consciousness. Initial management includes reversal of any immediately life-threatening issues. A rapid evaluation for reversible causes can be divided into patient (e.g., alcoholism, endocrine disorders), acute illness (e.g., sepsis, head trauma), complications (e.g., hypoxemia, hypovolemia, and electrolyte abnormalities), and iatrogenic factors (e.g., medications). Sepsis is a frequent cause of delirium. Further management is multimodal and includes altering environmental factors such as light and sound, restoration of the sleep–wake cycle, minimization of deliriogenic medications like narcotics and benzodiazepines, and initiation of antipsychotic medications to manage delirium.

Alcohol Withdrawal Syndrome

When patients who regularly abuse alcohol or benzodiazepines cease or reduce their intake, they risk withdrawal. Initial signs are hypertension, tachycardia, tachypnea, fever, and diaphoresis. These symptoms can occur within hours. Delirium usually occurs 2 to 3 days later. The most feared complication, seizures, may also occur at this stage.

Traumatic Brain Injury

SICU care for traumatic brain injury (TBI) involves reducing secondary injury from hypotension or hypoxemia. Any episodes of hypotension or hypoxemia can significantly impact outcome from TBI.

The Glasgow Coma Scale (see Chapter 9) is useful for categorizing the severity of TBI and following the patient's course. The Brain Injury Foundation and the Trauma Quality Improvement Program have published guidelines. Management of patients with severe TBI is focused on adequate tissue perfusion by control of intracranial pressure (ICP). Other interventions are discussed in Chapter 9.

Brain Death

Brain death is defined as the cessation of all functions of the brain. Diagnosis is set by state laws and hospital protocols. Before brain death is considered, any confounding issues must be ruled out. The examination for brain death includes the testing of all cranial nerves, no response to central painful stimuli, and apnea demonstrated with $PCO_2 > 60$ Torr.

SYSTEMIC INFLAMMATORY RESPONSE SYNDROME

Certain physiologic and laboratory parameters change from injury, infection, or inflammation. Together, these are called the systemic inflammatory response syndrome (SIRS). It is usually the first sign of an ongoing process, and it serves as a warning sign. The criteria for SIRS are listed in Table 6-2. If SIRS is present from infection or suspected infection, it is considered sepsis. If sepsis has progressed to impair an organ or body system, it is severe sepsis. Sepsis with hypotension is septic shock. A newer assessment tool, the Sequential

Organ Function Assessment (SOFA), can also be calculated to assess the severity of sepsis.

TABLE 6-2 Systemic Inflammatory Response Syndrome

Temperature	<36°C or >38°C
Heart rate	>90 beats/min
Respiratory rate	>20 breaths/min (or PaCO ₂ < 32 mm Hg)
Leukocyte count	<4,000 or >12,000 cells/mm ³ (or >10% bands)

Organ dysfunction is common in the SICU as a result of hypoperfusion or SIRS (Figure 6-6). If more than one system is affected, multiple-organ dysfunction syndrome (MODS) is present. Individual organ failure can be tabulated and scored (Table 6-3). The sum of the scores correlates with mortality. Mortality increases linearly up to more than 80% when four organs fail. The most common organ system that fails and requires support is the respiratory system, followed by the cardiac and renal systems.

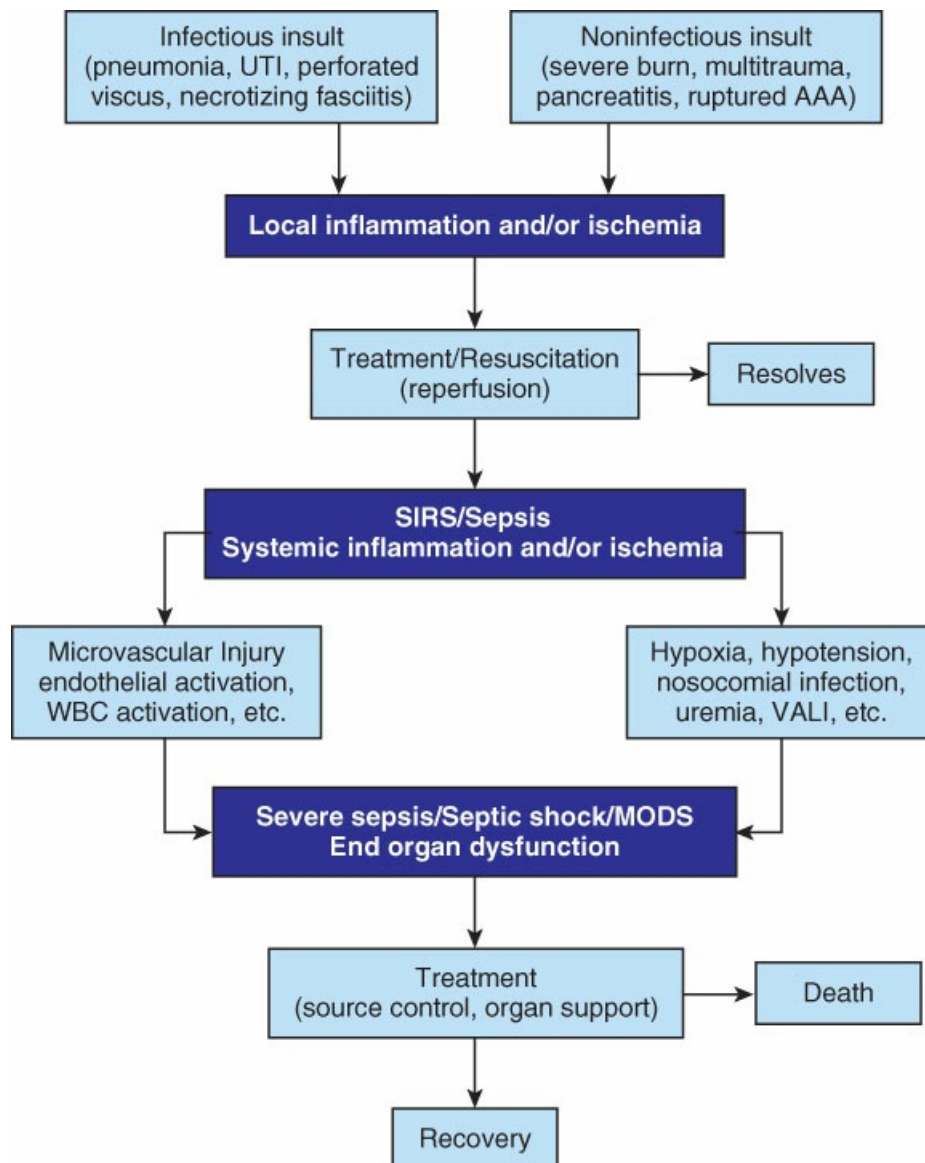

Figure 6-6 Pathophysiology of multiple-organ dysfunction. AAA, abdominal aortic aneurysm; MODS, multiple-organ dysfunction syndrome; SIRS, systemic inflammatory response syndrome; UTI, urinary tract infection; VALI, ventilator-associated lung injury; WBC, white blood count. (Reprinted with permission from Fischer JE, Bland KI, eds. *Mastery of Surgery*. 5th ed. Philadelphia, PA: Lippincott Williams & Wilkins; 2006:114.)

TABLE 6-3 Multiple-Organ Dysfunction Score

	Score				
Organ system	0	1	2	3	4
Respiratory (PO ₂ /FiO ₂)	>300	226–300	151–225	76–150	≤75
Renal (serum creatinine, mg/dL)	≤1.1	1.2–2.3	2.4–3.9	4.0–5.6	>5.7
Hepatic (serum bilirubin, mg/dL)	≤1.1	1.2–3.5	3.6–7.1	7.2–14.1	>14.2
Cardiovascular (PAR)	≤10	10.1–15	15.1–20	20.1–30	>30
Hematologic (platelet count, ×10 ³)	>120	81–120	51–80	21–50	≤20
Neurologic (GCS)	15	13–14	10–12	7–9	≤6

PAR = heart rate × (CVP/mean arterial pressure).

CVP, central venous pressure; GCS, Glasgow coma scale score; PAR, pressure-adjusted heart rate.

Adapted with permission from Marshall JC, Cook DJ, Christou NV, et al. Multiple organ dysfunction score: a reliable descriptor of a complex clinical outcome. *Crit Care Med*. 1995;23:1638–1652.

INFECTIOUS DISEASES

Sepsis remains a leading cause of death. Virtually any surgical intervention and the intravenous access and monitoring device utilized in the ICU places patients at additional risk for infections and sepsis. The Society of Critical Care Medicine has repeatedly revised guidelines for the treatment of sepsis as part of its Surviving Sepsis Campaign. Critical components include rapid identification of the sepsis with rapid SOFA score of altered mentation, systolic blood pressure (SBP) < 100 mm Hg and respirations >22 breaths/minute, aggressive goal-directed resuscitation with fluids and vasopressors for mean arterial pressure (MAP) >65 mm Hg, source control of the septic focus, and early administration of appropriate antibiotic therapy. Serum lactate and procalcitonin determine duration of resuscitation and antimicrobial treatment respectively.

In the SICU, secondary and tertiary peritonitis are frequently associated with appendicitis, diverticulitis, anastomotic dehiscence, and perforated ulcers. Another common source of sepsis in the SICU is ventilator-associated pneumonia (VAP). VAP occurs in 9% to 24% of patients with respiratory failure. Patients on the ventilator have a 3% per day risk of developing VAP. Development of pneumonia increases ICU stay and mortality. Simple things to prevent VAP include good oral hygiene, keeping the head of the bed elevated, and mobilizing patients. Good hand washing by healthcare workers prevents patient-to-patient cross-contamination and contamination of the ventilator circuit. Further, malnutrition weakens the immune system, emphasizing the need for nutritional support. These interventions are pooled into a ventilator bundle or protocol to help reduce VAP.

The optimal method of diagnosis of VAP in the ICU includes quantitative culture obtained by bronchoalveolar lavage (BAL) or protected specimen brush. Treatment with early, broad-spectrum coverage avoids inadequate or inappropriate coverage and increased morbidity and mortality. Antibiotics should be narrowed based on final culture results.

Urinary catheters are also a source of infection. Each day, the necessity of a catheter should be assessed to ensure removal as early as possible.

Antibiotics, although necessary in the SICU, can alter the flora in the colon, allowing *C. difficile* to flourish. Diagnosis is made by demonstrating the presence of the *C. difficile* toxin in a stool sample. Treatment is by administration of oral or intravenous metronidazole or oral vancomycin.

Critically ill patients, particularly those with hypotension, peripheral vascular disease, diabetes mellitus, mechanical ventilation, and parenteral nutrition, risk acalculous cholecystitis, which is caused by biliary stasis and ischemia of the gallbladder wall. Diagnostic criteria include wall thickening, pericholecystic fluid, and tenderness (Murphy sign) on ultrasound. Treatment includes broad-spectrum antibiotic coverage and placement of a cholecystostomy tube.

Another cause of sepsis is catheter-related blood stream infection (CRBSI). Any type of intravascular catheter poses a risk of CRBSI. Risk of sepsis increases with the location (femoral being the highest), the number of lumens, and the frequency of use, as well as with the use of parenteral nutrition. The need for intravascular catheters should be assessed on a daily basis.

END POINTS OF RESUSCITATION

For patients with shock, therapy needs to be early and aggressive (for further discussion of shock, see Chapter 5), but then treatment must be titrated with the use of appropriate monitoring, including hemodynamic parameters and evidence of adequate end organ perfusion.

Once the patient is adequately volume loaded, the next consideration is adequacy of cardiac output. Echocardiography can estimate cardiac output.

Measurement of either base deficit or lactate levels can reflect anaerobic metabolism. Base deficit is confounded by other causes of metabolic acidosis, such as alcohol intoxication, hyperchloremia, or preexisting acid-base disorders. Lactate can be increased in sepsis, even when global oxygen delivery is normal, because of inhibition of pyruvate dehydrogenase, cytopathic hypoxia, increased release of alanine from muscle, and decreased hepatic clearance.

PREVENTING COMPLICATIONS IN THE SICU

Other complications may arise that may increase morbidity and mortality. Deep vein thrombosis (DVT), with or without the associated PE, and SRMD are the most common. Prophylactic measures are employed in an effort to reduce the incidence of these complications.

Deep Vein Thrombosis

DVT, often within the large veins of the lower extremities and pelvis, may occur in 20% to 70% of hospitalized patients, depending on the patient population studied and surveillance strategy. Prophylaxis for

DVT includes early ambulation, compression stockings, pneumatic compression devices, and the administration of low-dose heparin (unfractionated or low molecular weight). The initial treatment of DVT requires therapeutic anticoagulation.

Stress-Related Mucosal Disease

SRMD has been seen historically in burn patients (Curling ulcer) and patients with TBI (Cushing ulcer) and may be significant in 3% to 6% of patients. Other patients at risk include those on mechanical ventilation, as well as those with major trauma or sepsis or those being treated with steroids.

ETHICS

Ethical issues frequently arise in the SICU, especially those focused on quality and end-of-life care. As patients develop multiple-organ system dysfunction or irreversible neurologic dysfunction, goals of care with the patient and/or family are discussed. The ethical principles of beneficence and nonmaleficence should direct the goals of care. Involvement by nursing staff, social services, palliative care services, and clergy is often helpful with these discussions.

CONCLUSIONS

Surgical patients frequently require critical care. The intensivist-led multidisciplinary critical care team must be able to manage the complexities involved in these patients in order to optimize patient outcomes. The challenge for the surgical intensivist is to simultaneously diagnose the patients' conditions, while initiating appropriate therapy focusing on the whole patient and their treatment goals.

SUGGESTED READINGS

- Barr J, Fraser GL, Puntillo K, et al. Clinical practice guidelines for the management of pain, agitation, and delirium in adult patients in the intensive care unit. *Crit Care Med*. 2013;41(1):263–306. doi:10.1097/CCM.0b013e3182783b72.
- Fan E, Brodie D, Slutsky AS. Acute respiratory distress syndrome. Advances in diagnosis and treatment. *JAMA*. 2018;319(7):698–710. doi:10.1001/jama.2017.21907.
- Plurad DS, Chiu W, Raja AS, et al. Monitoring modalities and assessment of fluid status: a practice management guideline from the Eastern Association for the Surgery of Trauma. *J Trauma Acute Care Surg*. 2018;84(1):37–49. doi:10.1097/TA.0000000000001719.
- Rhodes A, Evans LE, Alhazzani W, et al. Surviving sepsis campaign: International Guidelines for Management of Sepsis and Septic Shock 2016. *Crit Care Med*. 2017;45(3):486–552. doi:10.1097/CCM.0000000000002255.
- Singer M, Deutschman CS, Seymour CW, et al. The third international consensus definitions for sepsis and septic shock (sepsis-3). *JAMA*. 2016;315(8):801–810. doi:10.1001/jama.2016.0287.

Sample Questions

Questions

Choose the best answer for each question.

1. A 68-year-old woman in the SICU is comatose 10 days after a motor vehicle crash during which she sustained a fractured right femur treated with an intramedullary rod within 24 hours of the injury. There were no other injuries noted on admission. She remains intubated because of hypoventilation. Vital signs are blood pressure (BP) of 100/60 mm Hg and pulse of 52 beats/min. Her temperature is 35.4°C. Her physical exam is otherwise normal. The surgical site is healing, with no signs of infection. An electrocardiogram shows sinus rhythm with low-voltage QRS. Computed tomographic scan of her head is normal for her age. Laboratory studies show the following:

Hemoglobin: 8.2 g/dL

Sodium: 138 mEq/L

Potassium: 3.7 mEq/L

TSH: 16.4 μ U/mL (ref: 0.5 to 5.0 μ U/mL)

T4: 0.5 μ g/dL (ref: 5 to 12 μ g/dL)

What is the most likely diagnosis for her condition?

- A. Sick euthyroid syndrome
B. Thyroid storm
C. Myxedema coma
D. AICI
E. Graves' disease
2. A 70-year-old woman is hypotensive 2 days after undergoing an open low anterior resection for a sigmoid cancer. The surgery went well, with minimal blood loss. She was quite healthy and active prior to surgery. Since surgery, she has been receiving maintenance intravenous fluids and was stable until a few hours ago. Despite receiving boluses of normal saline and starting norepinephrine and vasopressin, she remains hypotensive. She is intubated because of lethargy and tachypnea. Her temperature is 37.4°C. Her abdomen is soft and tender only near the lower midline incision. There is minimal urine output from a Foley catheter. Laboratory studies show the following:

Hematocrit: 33% (36% the day before)

Sodium: 129 mEq/L

Potassium: 5.1 mEq/L

Glucose: 108 mg/dL

Arterial blood gases (ABGs) on 40% FiO₂-pH: 7.39

PCO₂: 38 mm Hg

PO₂: 130 mm Hg

U/A: no bacteria, negative leukocyte esterase

What is the most likely diagnosis?

- A. Hemorrhage
 - B. Anastomotic leak
 - C. PE
 - D. Acute adrenal insufficiency
 - E. Urosepsis
3. A 71-year-old man is in the ICU with septic shock secondary to pneumonia. His BP is 85/40 mm Hg and heart rate 95 beats/minute. Which of the following medications would be the most appropriate to use to treat his hypotension?
- A. Epinephrine
 - B. Dobutamine
 - C. Milrinone
 - D. Dopamine
 - E. Norepinephrine
4. A 90-year-old man becomes lethargic after repair of an incarcerated ventral hernia. He has not been eating well and is maintained on intravenous fluids. He has been receiving his usual dose of oral hypoglycemic medication, and his glucose is 600 mg/dL. Which of the following is associated with worsening hyperglycemia in a postoperative patient?
- A. Oliguria
 - B. Paralytic ileus
 - C. Reduced cardiac output
 - D. Hepatic encephalopathy
 - E. Central nervous system dysfunction
5. The nurse in the unit calls because the 60-year-old man postoperative day two from his pancreaticoduodenectomy develops a temperature of 38.4°C. His heart rate is 90 beats/minute, and his BP is 130/80 with 18 respirations a minute. What is the most common cause of fever for a postoperative patient in the first 48 hours following surgery?
- A. Wound infection
 - B. Atelectasis
 - C. SIRS
 - D. Bacteremia
 - E. Anesthetic reaction

Answers and Explanations

1. Answer: C

Although rare, myxedema coma is the most severe form of hypothyroidism. Typical features of this condition include mental status changes ranging from lethargy to coma, hypothermia, sinus bradycardia, low-voltage QRS complex on electrocardiogram (ECG), hypoventilation, and ileus. An elevated TSH

and severely depressed T4 levels confirm the diagnosis. Sick euthyroid syndrome may be an adaptation to critical illness and is noteworthy for a depressed T3 level. Thyroid storm is severe hyperthyroidism and has features opposite of myxedema coma, including fever, high-output cardiac failure, and nearly nondetectable TSH, with elevated T3 and T4 levels. The hallmark of AICI is hypotension refractory to fluids and vasoactive medications. For more information on this topic, please see the section on Endocrine Dysfunction.

2. Answer: D

AICI typically presents with hypotension refractory to fluid resuscitation and vasoactive medications. Ventilator dependence, hyponatremia, hyperkalemia, and hypoglycemia can occur but are less commonly attributed to the adrenal dysfunction. Although frequently seen with chronic adrenal insufficiency, hyperpigmentation, abdominal pain, nausea, weight loss, and fatigue are not typical symptoms in the critical care setting. For more information about this topic, please see the section on Adrenal section under Endocrine Dysfunction.

3. Answer: E

Dobutamine is a β -agonist. Milrinone is a phosphodiesterase inhibitor. Both are commonly used for the management of cardiogenic shock. Epinephrine and dopamine have mixed α - and β -receptor activity. Dopamine also stimulates dopaminergic receptors. Tachycardia is a frequent side effect. Norepinephrine stimulates mainly α receptors, with some β -receptor activity. Thus, it is the drug of choice for patients with distributive shock, for example, sepsis. For more information, see the section on Inotropes.

4. Answer: E

Hyperglycemia occurs in many critically ill and injured patients. Although diabetes may be the etiology in a few patients, hyperglycemia caused by increased sympathetic and adrenal activity and activation of the cytokine cascade are the most common causes in the critically ill patient. Hyperglycemia causes organ dysfunction in the cardiovascular, cerebrovascular, neuromuscular, and immunologic systems. Hyperglycemia induces cardiac arrhythmias, depletes intravascular volume because of osmotic diuresis, and increases urine output. The hyperglycemia leads to osmotic loads that dehydrate the brain and cause lethargy. For more information on this topic, please see the section on Glucose Disorders.

5. Answer: B

The criteria for SIRS are somewhat vague (see Table 6-3). Two criteria must be present, and there must be a plausible situation present (e.g., the normal physiology seen with exercise meets the criteria for SIRS). If SIRS is present from infection or suspected infection, this is called sepsis. If sepsis has progressed to impair the normal function of an organ or body system, it is called severe sepsis. Sepsis with hypotension is septic shock. When SIRS criteria are not fully met, one then follows the usual physiologic causes, and atelectasis is a very common cause of fever. For more information on this topic, please see the section on Systemic Inflammatory Response Syndrome.

Wounds and Wound Healing

Annesley W. Copeland, Shannon Fraser, Juliet Georgia Holder-Haynes, and Brian Lewis

A wound is a disruption of the normal anatomic relations of tissues as a result of injury. The injury may be intentional (e.g., an elective surgical incision) or unintentional (e.g., trauma). There is a complex interaction of the biochemical, cellular, and physiologic processes that lead to wound healing.

PHASES OF WOUND HEALING

Wound healing occurs in three phases: (1) inflammatory or substrate phase, (2) proliferative phase, and (3) maturation. Distinct biochemical and physiologic events characterize each phase and are correlated with gross morphologic changes in the wound.

Figure 7-1 shows an overview of the phases of normal wound healing, comparing cells and collagen concentrations with wound strength over time.

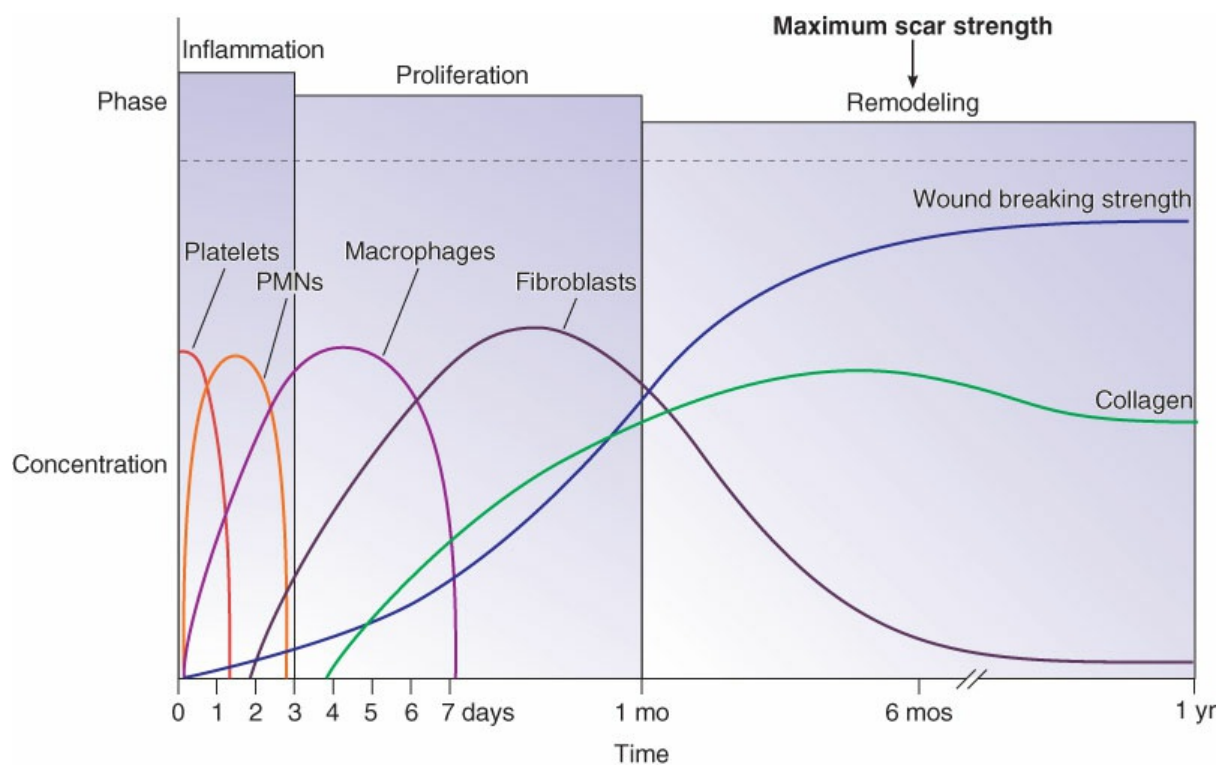

Figure 7-1 Phases of wound healing comparing cells and collagen concentrations with wound strength over

time. PMNs, polymorphonuclear leukocytes.

Primary Hemostasis

Primary hemostasis and recruitment of inflammatory cells occurs in the first 1 to 2 hours after injury. The first cellular elements to enter the wound are platelets, which come into contact with damaged collagen at the site of injury. The platelets release α granules that contain multiple growth factors, including platelet-derived growth factor and transforming growth factor- β . Inflammatory cells arrive and release a variety of cytokines and growth factors.

Substrate (Inflammatory) Phase

The substrate/inflammatory phase lasts approximately 3 days. The main cells involved are polymorphonuclear leukocytes (PMNs) and macrophages. PMNs appear first and remain the predominant cell for approximately 48 hours. PMNs are the origin of many inflammatory mediators, such as complement and kallikrein. Monocytes arrive after the PMNs, reaching maximum numbers approximately 24 hours later. Monocytes evolve into macrophages that debride the wound. Small numbers of bacteria can be neutralized by the macrophages that are present; however, if a large number of bacteria are present, the leukocytes will be overwhelmed, and clinical infection of the wound will result.

Proliferative Phase

As debris and bacteria are being removed from the wound, substrates for collagen synthesis are being assembled. The proliferative phase is the second stage of wound healing; it begins on day 3 and continues for approximately 6 weeks. It is characterized by additional cellular migration and proliferation, angiogenesis, and the production of collagen in the wound, which results in an increase in wound strength. The primary cell in this phase is the fibroblast. Collagen deposition begins between 3 and 5 days after the initial trauma and peaks around 4 to 6 weeks. At 1 week after injury, a wound possesses only 5% of its final tensile strength; at 1 month, it has 50%. A completely healed wound maintains 80% of the skin's original tensile strength (Figure 7-2).

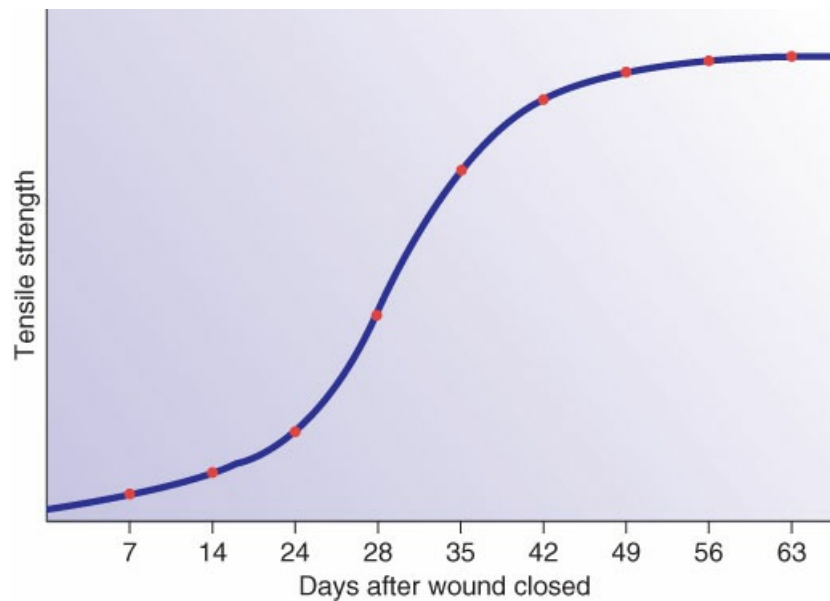

Figure 7-2 Wound tensile strength as a function of time.

Maturation Phase (Remodeling)

The third phase is the maturation phase, characterized by the remodeling and strengthening of collagen in the wound by intermolecular cross-linking. The wound scar gradually flattens and becomes less prominent and more pale and supple. Wound maturation in the adult takes at least 6 and sometimes up to 12 months.

APPROACHES TO WOUND MANAGEMENT

Acute wounds include all surgical incisions as well as wounds sustained as a result of acute trauma. Acute wounds are expected to pursue the normal phases of wound healing previously described in an orderly and timely manner, culminating in full epithelialization and formation of a scar. Acute wounds may be managed in one of several ways. The single greatest deterrent to normal wound healing is infection, and it is this fact that informs the choice of wound management.

Primary Intention

The most common method is to primarily close the wound, resulting in *healing by primary intention*. The term applies to all surgical incisions and lacerations that are closed with sutures, staples, adhesive, or any technique by which the surgeon intentionally approximates the epidermal edges of a wound. It also includes tissue transfer techniques and flaps that may be employed by plastic surgeons to close larger defects. Primarily closed wounds are generally fully re-epithelialized within 24 to 48 hours, at which time a surgical dressing may be removed. The advantages of this approach to wound management are that it is easiest for the patient to manage, there is a rapid return of function of the wounded part, and the final cosmetic result is superior. The one major disadvantage of primary closure of a wound, however, is the risk of wound infection that can occur in the closed space created.

Secondary Intention

An alternative to primary closure of a full-thickness wound is to leave it open or let it *heal by secondary intention*. Classically, these wounds are treated with “wet-to-dry” dressings or negative-pressure wound therapy, which consists of a porous sponge placed into the wound and connected to negative pressure. The negative pressure applied stimulates more rapid closure of the wound, while simultaneously promoting drainage and creating a moist wound environment favorable for the ingrowth of granulation tissue. Granulation tissue, characterized by friable reddish moist “granules” of tiny capillary buds, will form in the base of the open wound (Figure 7-3). Epithelial cells cannot migrate across granulation tissue, however, so healing in secondary intention occurs primarily by wound contraction. Myofibroblasts at the edges of the wound gradually draw the edges of the wound together. Wound contraction occurs to a greater extent in areas of the body where the surrounding tissues are redundant, such as the abdomen and buttock, and is not as pronounced in areas such as the scalp or pretibial area where the skin is taut. The disadvantages of leaving a wound open are that daily dressing changes are required until the wound is healed. Costs are greater, and dressing changes are uncomfortable for the patient. The one advantage of applying this method of wound management is that wound infection is virtually impossible. Thus, secondary intention is utilized in wounds that are highly contaminated, such as a subcutaneous abscess after incision and drainage, or where the likelihood of surgical site infection is deemed too great.



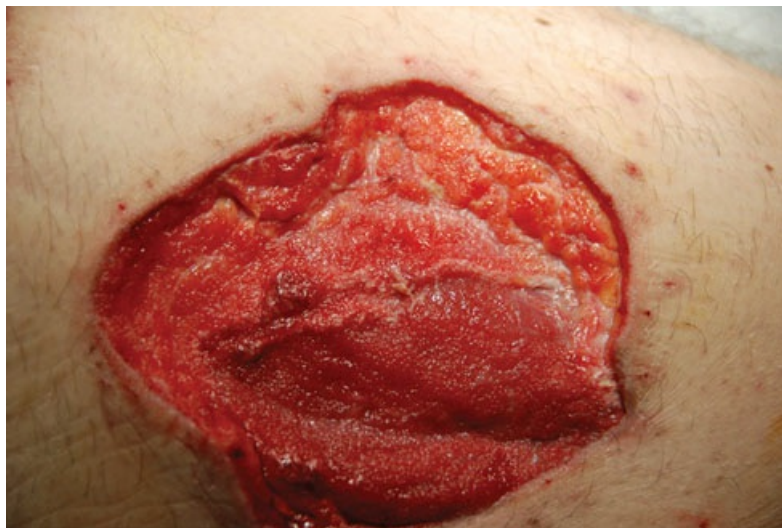

Figure 7-3 Granulation bed.

Delayed Primary Closure

In delayed primary closure (DPC), sometimes called *healing by tertiary intention*, the wound is initially managed as a secondary intention. After approximately 5 days, when the wound is clean and granulation tissue is abundant, the wound edges are actively approximated. This approach is successful because granulation tissue, while not sterile, is extremely vascular and is highly resistant to infection. DPC combines the advantages of primary wound closure in terms of final cosmetic result and rapid return to function, while significantly reducing the risk of wound infection.

Skin Grafting

For large surface area full-thickness wounds that cannot be closed, an alternative to the lengthy process of healing by secondary intention is skin grafting. Split-thickness skin grafts consist of epidermis and a portion of the underlying dermis, which are harvested (Figure 7-4). For the first 48 hours, the grafted skin derives its nutrients by passive absorption from the recipient bed, a process known as imbibition. Thereafter, the graft becomes revascularized and adherent to the bed, and each interstice closes as a result of a combination of contraction and epithelialization, closing the wound.



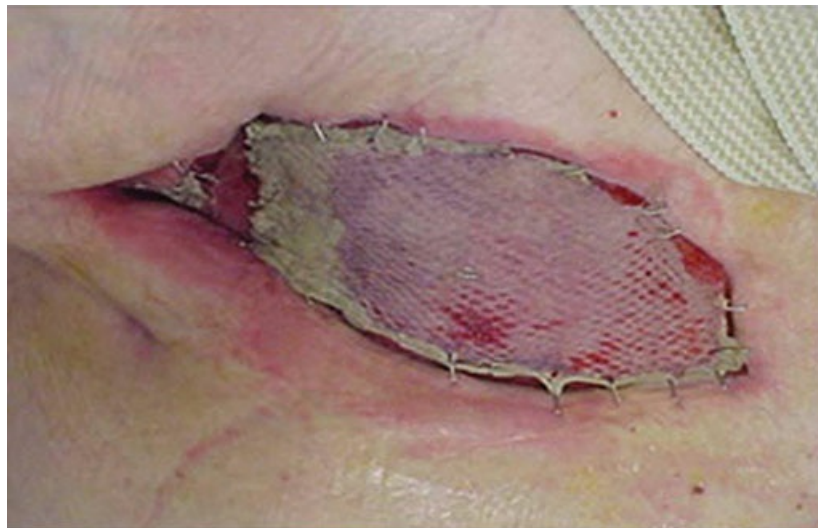

Figure 7-4 Initial placement of split-thickness skin graft.

FACTORS THAT AFFECT WOUND HEALING

Many local and systemic factors affect wound healing. The physician should be actively working to correct any abnormality that can prevent or retard wound healing (Table 7-1).

TABLE 7-1 Factors That Affect Wound Healing	
Local Factors	Systemic Factors
• Infection • Ischemia • Hematoma • Seroma • Foreign body • Hypoxia • Radiation • Obesity • Tension	• Malnutrition • Diabetes mellitus • Corticosteroid use • Chronic illness • Cancer • Immune deficiency states • Smoking • Old age

Local Factors

Meticulous care of the wound is important. Infection decreases the rate of wound healing and detrimentally affects proper granulation tissue formation, decreases oxygen delivery, and depletes the wound of needed nutrients. Wounds must be cleaned and debrided of all nonviable tissue. All wounds have some degree of

contamination; if the body is able to control bacterial proliferation in a wound, that wound will heal. The use of cleansing agents helps reduce contamination. Grossly contaminated wounds should be cleaned as completely as possible to remove particulate matter (foreign bodies) and should be irrigated copiously with saline. Highly contaminated wounds should be left open to heal by secondary intention. Physicians should keep in mind the potential for *Clostridium tetani* in wounds with devitalized tissue and administer tetanus prophylaxis as indicated.

Bleeding must be controlled to prevent hematoma formation. Hematomas and seromas may become infected and can disrupt the wound, impairing wound healing.

Hypoxia and ischemia, from any cause, impede healing by reducing the amount of nutrients and oxygen that are available at the wound site. Radiation affects local wound healing in a peculiar way because of the decreased vascularity and increased fibrosis in irradiated tissues. Because adipose tissues are relatively poorly vascularized, obesity is a risk factor for poor wound healing.

Systemic Factors

In addition to controlling local factors, the physician must address systemic issues that can affect wound healing. Nutrition is an extremely important factor in wound healing. Patients need adequate protein and calories to support wound healing. Folic acid is critical to the proper formation of collagen. Vitamin C deficiency has long been recognized to cause scurvy, which is characterized by impaired wound healing, as well as cutaneous sores and a hemorrhagic gingivitis. Vitamin E is an antioxidant, aids in immune function and fibroblast stimulation, and inhibits prostaglandin synthesis. Selenium is important for lymphocyte function and protects membranes from free radical damage. Zinc is possibly the most essential element for wound healing, because zinc deficiency leads to decreased fibroblast proliferation, decreased collagen synthesis, and likely decreased lymphocyte cellular immunity. Adequate fat intake is required for the absorption of vitamins D, A, K, and E. Vitamin K is essential for the synthesis of clotting factors II, VII, IX, and X; decreased clotting factors can lead to hematoma formation and altered wound healing. Vitamin A increases the inflammatory response, increases collagen synthesis, and increases the influx of macrophages into a wound. Magnesium is required for protein synthesis, and zinc is a cofactor for RNA and DNA polymerase. Deficiency of any one of these nutrients, vitamins, or trace elements will adversely affect wound healing.

Poorly controlled diabetes mellitus results in hyperglycemia, which directly impairs wound healing and alters collagen formation. Hyperglycemia also inhibits neutrophil, fibroblast, and endothelial cell proliferation within the wound.

Certain medications will also impair wound healing. For example, corticosteroids blunt the inflammatory response, decrease the available vitamin A in the wound, and alter the deposition and remodeling of collagen. Cancer chemotherapy agents, including those that cause neutropenia as well as those that inhibit angiogenesis, negatively affect wound healing.

Chronic illnesses (including immune deficiency, cancer, uremia, liver disease, and jaundice) will predispose patients to infection, protein deficiency, and malnutrition, which, as noted previously, can affect wound healing.

Smoking has a systemic effect by decreasing the oxygen-carrying capacity of hemoglobin, and hypoxia results in a decrease in oxygen delivery to a wound, which retards healing. Smoking may also decrease collagen

formation within a wound. Every physician should encourage patients to stop smoking for general health reasons.

MANAGEMENT OF CHRONIC WOUNDS

A chronic wound is one in which the reparative processes of normal wound healing, as described above, fail to occur in an orderly and timely sequence. Most often, chronic wounds are stalled in the inflammatory phase of healing and have poor granulation tissue formation, altered cell cycles, and biochemical imbalances. Examples include a diabetic foot wound, venous stasis ulcers, fistula-in-ano, and chronic osteomyelitis.

Chronic wounds are clinically challenging to manage and require time and patience. Malnutrition, uremia, and the hyperglycemia of diabetes are examples of systemic factors that retard healing. Edema, infection, arterial insufficiency (ischemia), fecal soiling, and pressure on the wound are examples of local factors that can impair healing. Appreciation of the role of these factors and judicious intervention to counter them are key to successful management.

Advanced Care for Chronic Wounds

Management of chronic wounds requires a significant investment of resources, and many novel and technically sophisticated methods for stimulating wound healing have been devised in recent decades. Compared with medical interventions for other diseases, wound care therapy has not been as rigorously subjected to randomized prospective trials, and there is not much clear evidence that any one of these modalities has better efficacy than conventional care or other advanced modalities. Nonetheless, all of these newer treatments have developed proponents and seem to have a place in the management of chronic wounds. Some of these modalities include the following:

1. Intermittent negative-pressure wound therapy
2. Topical foams and occlusive dressings to promote a moist wound environment
3. Topical growth factors and collagen preparations to promote healing
4. Topical broad-spectrum antimicrobial compounds
5. Topical enzymatic debridement preparations
6. Biologic (cell-based) dressings
7. Hyperbaric oxygen therapy

SUGGESTED READINGS

Bainbridge P. Wound healing and the role of fibroblasts. *J Wound Care*. 2013;22(8):407–412.

Bryant R, Nix D, eds. *Acute & Chronic Wounds: Current Management Concepts*. 5th ed. St. Louis, MO: Elsevier; 2016.

Greaves NS, Ashcroft KJ, Baguneid M, et al. Current understanding of molecular and cellular mechanisms in fibroplasia and angiogenesis during acute wound healing. *J Dermatol Sci*. 2013;72(3):206–217.

Huang C, Leavitt T, Bayler LR, et al. Effect of negative pressure wound therapy on wound healing. *Curr Probl Surg*. 2014;51(7):301–331.

Zielins E, Atashroo D, Zeshaan M, et al. Wound healing: an update. *Regen Med*. 2014;9(6):817–830.

Sample Questions

Questions

Choose the best answer for each question.

1. The passive absorption of nutrients by a skin graft from the recipient wound bed is called
 - A. epithelialization.
 - B. revascularization.
 - C. imbibition.
 - D. granulation.
 - E. healing by secondary intention.
2. A 45-year-old female presents to the emergency department with a 2-day history of nausea, anorexia, and right lower quadrant abdominal pain. Her computed tomography shows appendicitis with a localized abscess. Her intraoperative findings include perforation of the base of the appendix involving the cecum. You convert to an open procedure through a midline incision. After completing the procedure, you close the fascia but leave the skin and subcutaneous tissue layers open. The wound is packed with moist gauze and then covered with dry gauze and tape. This is an example of
 - A. primary closure.
 - B. healing by secondary intention.
 - C. DPC.
 - D. skin graft closure.
 - E. None of the above
3. A 68-year-old female undergoes an emergency exploratory laparotomy for an incarcerated ventral incisional hernia. Her abdominal wall closure includes placement of a mesh underlay. On postoperative day 6, a wound hematoma is discovered. The wound is left open to heal via secondary intention. Her past medical history is remarkable for obesity, lupus, type 2 diabetes, hypertension, and tobacco use. Smoking affects wound healing via
 - A. inhibition of prostaglandin synthesis.
 - B. inactivation of factors II, VII, IX, and X.
 - C. decreased oxygen-carrying capacity of hemoglobin.
 - D. decreased collagen formation.
 - E. C and D
4. You perform an uncomplicated open umbilical hernia repair on a 22-year-old triathlete. On postoperative day 5, he calls to ask you if he can start swimming. You inform him the following:
 - A. He can resume swimming because the wound possesses 100% of its initial tensile strength.
 - B. His wound possesses only about 5% of its final tensile strength.
 - C. He can resume swimming without a dressing, because the wound possesses 80% of its initial

- tensile strength by postoperative day 2.
- D. At 1 month, the wound possesses 50% tensile strength.
 - E. B and D
5. A paraplegic nursing home resident presents for evaluation of a sacral ulcer. There is overlying eschar at the edges, along with necrotic fat. The wound is surgically debrided and a wound vac is placed. Negative-pressure therapy has the following effects:
- A. Stimulates more rapid closure of the wound
 - B. Creates a moist environment favorable for ingrowth of granulation tissue
 - C. Combines the advantage of primary closure and rapid return to function
 - D. A and B
 - E. A, B, and C

Answers and Explanations

1. Answer: C

For the first 48 hours following skin grafting, the grafted skin derives its nutrients by passive absorption from the recipient bed, a process known as imbibition. Thereafter, the graft becomes revascularized and adherent to the bed, and each interstice closes as a result of a combination of contraction and epithelialization, closing the wound. For more information on this topic, please see the section on Skin Grafting.

2. Answer: B

This wound involves a perforated viscus with an abscess and is, therefore, a dirty wound. Leaving the wound open allows it to heal by secondary intention from the base upward through granulation tissue ingrowth. Wet-to-dry dressings provide debridement of infected and devitalized tissue, reducing the bacterial load. Wet-to-dry dressings also provide a moist environment favorable for granulation tissue ingrowth. Granulation tissue, characterized by friable reddish moist “granules” of tiny capillary buds, will form in the base of the open wound. Healing by secondary intention occurs primarily by wound contraction. Myofibroblasts at the edges of the wound gradually draw the edges of the wound together. For more information on this topic, please see the section on Secondary Intention.

3. Answer: E

Smoking has a systemic effect by decreasing the oxygen-carrying capacity of hemoglobin, and hypoxia results in a decrease in oxygen delivery to a wound, which retards healing. Smoking may also decrease collagen formation within a wound. Every physician should encourage patients to stop smoking for general health reasons. For more information on this topic, please see the section on Factors That Affect Wound Healing.

4. Answer: E

At 1 week after injury, a wound possesses only 5% of its final tensile strength; at 1 month, it possesses 50%. The proliferative phase is the second stage of wound healing and lasts from day 3, continuing for

approximately 4 to 5 weeks. The primary cell in this phase is the fibroblast. Collagen deposition begins between 3 and 5 days after wounding and peaks around 4 to 6 weeks.

For more information on this topic, please see the section on Proliferative Phase.

5. Answer: D

Wound vac devices consist of a porous sponge placed into the wound connected to negative pressure. Negative-pressure therapy applied to the wound is a method of wound healing that promotes new tissue growth and assists in contraction of the wound. For more information on this topic, please see the section on Secondary Intention.

Surgical Infection

Ho H. Phan and Tiffany Lasky

The term *surgical infection* refers to infections that occur postoperatively and that are associated with the surgical sites, as well as *de novo* infections that require urgent surgical evaluation and treatment. Many of these infections are community acquired, requiring simple bedside incision and drainage; however, more complex and invasive infections prompt exploration, operative drainage, and radical debridement. This chapter reviews the basic principles associated with surgical infections including the risks, sources, diagnosis, and treatment for many commonly seen diseases.

PATHOGENESIS OF INFECTION

Scheduled operations, traumatic injury, and nontraumatic local bacterial invasion can all lead to severe infections that may require surgical intervention. Following bacterial soilage of host tissues, the body initiates a well-defined process of host defense. There are several host factors that will affect bacterial virulence and the cellular host response, which in turn alter the pathogenesis of the infectious disease (Table 8-1). Retained wound hematomas provide an iron-rich environment that will potentiate bacterial growth, whereas the hemoglobin content will inhibit the effectiveness of the neutrophil response in eradicating the microorganisms. Blood is an excellent bacterial growth agar, and meticulous care must be given prior to wound closure in obtaining hemostasis. Likewise, dead tissue provides a means of bacterial growth not well penetrated by host defenses. Careful wound debridement and irrigation of all nonviable tissue is necessary for adequate healing. Foreign bodies, such as suture, drains, urinary catheters, and intravenous catheters, provide potential portals of bacterial entry and must be evaluated for their risk of infection versus benefit and necessity for patient care.

TABLE 8-1 Risk Factors That Increase the Incidence of Surgical Infection

Local Wound	Systemic
Wound hematoma	Advanced age
Necrotic tissue	Shock (hypoxia, acidosis)
Foreign body	Diabetes mellitus
Obesity	Protein-calorie malnutrition
Contamination	Acute and chronic alcoholism
	Corticosteroid therapy

Cancer chemotherapy
Immunosuppression (acquired and induced)
Remote site infection

Systemic factors (e.g., shock, hypovolemia, hypoxia, comorbid disease) will also affect the host response to infection. Shock leads to tissue hypoperfusion and a metabolic acidosis that weakens host defense mechanisms. Hypoperfusion of end-organ tissue and subsequent cellular dysfunction increases septic complications in patients who have traumatic injury or who are postoperative from elective surgery. Oxygenation is an essential metabolic component for phagocytosis and intracellular killing. Inadequate oxygen delivery (related to both hypoperfusion and inadequate oxygenation) results in acidosis at the site of bacterial contamination and will significantly increase the likelihood of subsequent infection. Patient comorbid diseases must also be considered when assessing infection risk. Patients with diabetes have impaired neutrophil function and microcirculatory disease, whereas obese patients frequently have poor tissue perfusion secondary to poor blood supply in adipose tissue. Malnutrition will increase the vulnerability of the host to infection and alcoholism impairs the host immune response. The use of systemic corticosteroids is common in many disease states. Steroid use, cancer chemotherapy, and transplant immunosuppression will all greatly increase the host risk for postoperative or surgical infection. A chronic disease that alters immune system function also poses infectious risk following injury or surgery.

PREVENTION OF SURGICAL INFECTIONS

Mechanical Preparation

The prevention of surgical site infections (SSI) begins with adequate wound preparation. Most surgical infections are due to contamination of the patient's own endogenous flora. Therefore, appropriate preparation of the surgical site is necessary to minimize the source of contamination. The patients should shower or bathe with soap or antiseptic agent on the night before the day of operation. Body hair should be clipped, not shaven, to prevent skin irritation and breakdown that can create a portal of bacterial entry into the wound bed. Hair removal should occur immediately before the planned procedure. Skin preparation should include the use of an alcohol-based antiseptic agent to reduce the number of endogenous flora. The sterile attire and aseptic techniques utilized are also designed to minimize the source of intraoperative contamination. Reducing operative time, maintaining normothermia, and controlling the glucose level during the procedure have also been shown to significantly reduce the rate of SSI.

Good surgical technique also plays a role in the reduction of postoperative infection. Devitalized tissue and foreign materials should be debrided to effectively remove any nidus for bacterial growth. Likewise, adequate hemostasis and the lavage of any large blood clots from the wound will reduce the risk for SSI. Maintenance of adequate tissue perfusion and oxygenation by intraoperative volume replacement and oxygen supplementation may also reduce SSIs.

Perioperative Antibiotics

The use of perioperative prophylactic antibiotics relates to the magnitude of surgical intervention and the

presumptive microbes to be encountered in the elective surgical setting. Adequate dosing of the antibiotic to obtain maximal tissue and serum concentration at the time of making the incision is necessary for infection prevention. In general, antibiotics administered after the contaminating event are not effective in the prevention of surgical infections. The use of preoperative antibiotics has been shown to reduce the rate of SSIs, leading to a reduction in intensive care unit and hospital length of stay, hospital costs, risk of readmission, and mortality.

To insure adequate serum and tissue levels, initial antibiotics are given within 1 hour prior to the incision. Some agents, such as fluoroquinolones and vancomycin, require administration over 1 to 2 hours; therefore, the administration of these agents should begin 120 minutes before surgical incision. Intraoperative redosing is needed if the duration of the procedure exceeds two half-lives of the antibiotic or if there is excessive blood loss during the procedure. The chosen agent should be well tolerated and safe, have a long half-life, and possess an antimicrobial spectrum appropriate for the planned procedure. The Surgical Infection Society Guidelines for the selection of prophylactic antibiotics for some common surgical procedure types is outlined in Table 8-2.

TABLE 8-2 Prophylactic Antibiotic Selection for Elective Surgery		
Surgical Procedure	Recommended Agents	Agents for Patients with β -lactam Allergy
Cardiac or vascular	Cefazolin, cefuroxime	Clindamycin, vancomycin
Orthopedic	Cefazolin	Clindamycin, vancomycin
Gastroduodenal	Cefazolin	Clindamycin or vancomycin + aminoglycoside or aztreonam or fluoroquinolone
Biliary tract	Cefazolin, cefoxitin, cefotetan, ceftriaxone, ampicillin-sulbactam	Clindamycin or vancomycin + aminoglycoside or aztreonam or fluoroquinolone
Small intestine	Cefazolin + metronidazole, cefoxitin, cefotetan	Clindamycin + aminoglycoside or aztreonam or fluoroquinolone
Colorectal	Cefazolin + metronidazole, cefoxitin, cefotetan, ampicillin-sulbactam, ceftriaxone + metronidazole, ertapenem	Clindamycin + aminoglycoside or aztreonam or fluoroquinolone, metronidazole + aminoglycoside or fluoroquinolone
Hysterectomy	Cefazolin, cefotetan, cefoxitin, ampicillin-sulbactam	Clindamycin or vancomycin + aminoglycoside or aztreonam or fluoroquinolone

From Surgical Infection Society. Guidelines for antimicrobial prophylaxis in surgery. *Am J Health Syst Pharm.* 2013;70:195–283.

Perioperative antibiotic use requires an understanding about the type of case to be performed and the level of contamination perceived (Table 8-3). Clean cases with little risk of contamination do not require antibiotic coverage. However, prophylaxis is utilized in clean cases where prosthetic material (i.e., mesh, vascular graft orthopedic device) is used as a means to reduce the likelihood of device infection. For cases in which there is a risk of minimal endogenous contamination (clean-contaminated), the source must be considered, because the SSI risk for these cases is three times higher than that of clean cases. Upper intestinal tract surgery requires Gram-positive and Gram-negative coverage, whereas lower intestinal tract surgery requires the addition of anaerobic coverage. Contaminated cases involve gross spillage from bowel perforation and polymicrobial

bacterial involvement. The overall risk of site infection for contaminated cases increases 5- to 10-fold over clean cases. Dirty wounds involve existing contaminated or established infection and are at the highest risk for infection to develop, reaching approximately 50% in most series. Antibiotics are considered therapeutic in these cases with dirty wounds.

TABLE 8-3 Classification of Surgical Wounds Based on Level of Contamination

Wound	Bacterial Contamination	Source of Contamination	Infection Frequency (%)	Examples
Clean	Gram-positive	Operating room environment, surgical team, patient's skin	3	Inguinal hernia, thyroidectomy, mastectomy, aortic graft
Clean contaminated	Polymicrobial	Endogenous colonization of the patient	5–15	Elective colon resection, gastric resection, gastrostomy tube, common bile duct exploration
Contaminated	Polymicrobial	Gross contamination	15–40	“Spill” during elective GI surgery, perforated ulcer
Dirty	Polymicrobial	Established infection	40–50	Drainage of intra-abdominal abscess, resection of infarcted bowel

GI, gastrointestinal.

Perioperative antibiotic therapy is continued in the postoperative setting for less than 24 hours. For the majority of surgical cases, antibiotic infusion for more than 24 hours has been shown to increase bacterial resistance and have no further improvement on SSI rates. In certain surgical interventions, such as cardiac surgery, use may be extended to 48 hours. When antibiotics are used to treat existing infection, the empiric agent is usually continued until specific cultures dictate a more specific agent. Should the prophylactic agent need to be extended for treatment of established infection, such as would occur with ruptured appendicitis, appropriate chart documentation should indicate the shift from prophylaxis to a treatment modality.

ESTABLISHED INFECTION

Surgical infections can be grouped as community acquired or hospital acquired. Community-acquired infections are processes that were present before and, in many cases, are the reason the patient requires treatment. Hospital-acquired infections occur as a consequence of or during treatment and are termed *nosocomial*.

Nosocomial Infections

Nosocomial infection is by far the most common complication affecting hospitalized patients. It is estimated that 5% of hospitalized patients will acquire at least one nosocomial infection during their stay. Nosocomial infections are associated with a significant increase in morbidity and mortality and are often preventable. The treatment of nosocomial infection is largely supportive: control the source of infection by drainage or debridement, initiate appropriate antibiotic treatment, and support failing organs. Prevention, whenever possible, is the best treatment.

Choosing the correct empiric antibiotic for the right indication can have a significant impact on the outcome of patients with nosocomial infections. For example, up to 30% of patients with catheter-related bloodstream infections have inadequate antimicrobial therapy. The mortality for these patients is twice that of patients with adequate antimicrobial coverage. Similar findings have been demonstrated in patients with ventilator-associated pneumonia. Essentially, the risk of mortality is increased when empiric antibiotic therapy is delayed or inadequate. Therefore, early and appropriate diagnosis and treatment of infections should be a major priority in hospitalized patients.

Postoperative Fever

Fever that occurs in the postoperative period can be an early indication of developing infection. The traditional six “Ws” listed in Table 8-4 provide a systematic approach to help identify an etiology for the fever. Early temperature elevation is usually due to pulmonary atelectasis, which usually responds to deep breathing exercises and expectoration of secretions from the airway. Later in the postoperative course, fever points to the surgical wound, urinary tract, intravenous catheter site phlebitis, or deep vein thrombophlebitis as potential sources. The development of deep infections or abscess is usually identified as a late occurrence. Drug fever is an unusual event and should be considered only when all other obvious causes of fever have been ruled out. A postoperative fever should stimulate a careful patient examination and chart review to identify an etiology. Antibiotic treatment should be initiated only when a specific infectious source has been identified.

TABLE 8-4 The Ws of Postoperative Fever

Site/Source	Postoperative Timing (d)
Wind	1–2
Water	2–3
Wound	3–5
Walking	5–7
“W” abscess	7–10
Wonder drugs	Any time, provided other etiologies have been ruled out

Surgical Site Infections

SSIs account for approximately 20% of all hospital-acquired infections, leading to increased cost and prolonged hospitalization, and are divided into categories on the basis of the level of tissue penetration. The diagnosis of superficial surgical infection is made in the majority of cases with examination of the incision and surrounding skin demonstrating erythema and purulent drainage. For deep SSI and organ-space infection, fever and/or leukocytosis may also be present.

Superficial SSI involves the skin and subcutaneous tissues and is the most common type of SSI. Clinically, it ranges from simple cellulitis to overt infection of the wound bed above the fascia. Treatment includes oral antibiotics (Gram-positive coverage) for cellulitis and reopening of the wound for those infections with purulent drainage.

Deep SSIs extend into the muscle and fascia. Treatment of deep SSIs requires reopening of the wounds

and frequently sharp surgical debridement of the necrotic tissue. Deep SSI of abdominal wounds can lead to fascial necrosis and fascial dehiscence. In some of these cases, debridement of necrotic fascia and reapproximation is the best treatment course to prevent evisceration of abdominal contents. In more severe cases, the infections can spread along the fascial plane, causing fascial necrosis, systemic infection, and sepsis. Source control with radical debridement and intravenous broad-spectrum antibiotics is required for successful treatment in these severe infections. Because of extensive tissue loss, reconstruction of the abdominal wall in these cases can be challenging.

Organ-space SSIs are infections that involve the body cavity where the operations were performed. These infections include secondary peritonitis, intra-abdominal abscess, and empyema. They are often related to inadequate source control from the original bacterial contamination event. Sometimes, a subfascial collection can manifest as wound drainage as the abscess attempts to extrude itself from the deeper space between fascial sutures. This can be difficult to differentiate from deep SSIs without the help of imaging studies. Intra-abdominal infections are usually polymicrobial, and broad-spectrum empiric antibiotic coverage should be started when the diagnosis is made. Anaerobic coverage should be considered on the basis of the most likely source and indigenous bacterial contaminants. Intrathoracic infections are less frequently polymicrobial, and antibiotic selection should be targeted at the most commonly occurring organisms for each patient's particular disease state. Patients with deep-space infections can become quite ill very quickly because of systemic extension of the infection and sepsis. Rapid diagnosis and treatment is necessary to prevent further morbidity and mortality. Computed tomography (CT) with contrast is a helpful diagnostic tool when this type of infection is suspected. Many isolated collections are amenable to percutaneous drainage utilizing radiographic guidance; however, those with ongoing contamination from infected implanted devices or anastomotic breakdown will require operative intervention.

Intra-Abdominal Infections

Intra-abdominal infections following abdominal surgery is a type of organ-space SSI. Postoperative intra-abdominal infection generally manifests in two clinical settings. The first and less common setting is diffuse peritonitis with florid sepsis. This is usually associated with major dehiscence of a bowel anastomosis or perforation with gross spillage of enteric or biliary contents. In these cases, reoperation is required for source control. Diffuse abdominal pain, peritonitis, fever, leukocytosis, and toxic septic state (rather than imaging studies) are the most important indicators of the need for reoperation in this setting. The second and more common setting is intra-abdominal abscess formation resulting from small anastomotic leak or intraoperative contamination. Usually, persistent fever, leukocytosis, or ileus prompts the workup for intra-abdominal abscess. CT with enteric and intravenous contrast is the most useful diagnostic test to evaluate for intra-abdominal abscess, demonstrating a well-organized fluid collection with peripheral contrast enhancement. Percutaneous drainage guided by ultrasound or CT is the initial intervention of choice for localized accessible abscesses. Operative source control is needed when there is (1) a source of ongoing contamination such as bowel perforation or an anastomotic leak or fistula, (2) devitalized tissue requiring debridement, (3) failure of percutaneous drainage, or (4) progression to generalized peritonitis.

In all cases of intra-abdominal infections, primary source control is an imperative step in the treatment plan. Systemic antibiotics alone will seldom be adequate therapy. Antibiotic therapy for intra-abdominal

infections should appropriately cover the organisms that are inherent in the source of contamination. After adequate primary source control, the duration of antibiotics for intra-abdominal infections should not be longer than 2 days after resolution of fever and leukocytosis. A recent randomized controlled trial (STOP-IT) demonstrated similar outcome in patients with intra-abdominal infections treated with a 4-day course of antibiotics compared with those treated with a longer course.

Empyema

Pleural effusions are common in complicated surgical patients. Most often these are caused by volume overload, sympathetic effusions, or parapneumonic effusion. When a postoperative patient with systemic signs of infection (fever, systemic inflammatory response syndrome, leukocytosis) develops a pleural effusion, the composition of the fluid should be determined by thoracentesis. A transudative effusion is caused by increased hydrostatic forces and has low protein content, whereas an exudative effusion is caused by increased permeability and has high protein content. Determining the fluid lactate dehydrogenase (LDH), glucose, pH, cell count, and Gram stain can help determine the type of effusion. Exudative effusions due to inflammation have a pH <7.2, a glucose <60 mg/dL, and/or a LDH > 3× serum levels. They may be Gram stain or culture positive, although in up to one-third of patients with empyema, organisms are not identified in the fluid. The diagnosis can usually be confirmed by CT scan and the identification of a loculated rim-enhancing pleural collection. In symptomatic patients or in patients with effusions associated with the characteristics of an exudate on thoracentesis sampling, adequate drainage of the pleural space should be accomplished. Although repeat therapeutic thoracentesis may be sufficient in some cases, surgical drainage is usually required either with video-assisted thoracic surgery or, for more advanced cases, thoracotomy and decortication.

Hospital-and Ventilator-Associated Pneumonia

Hospital-associated pneumonia and ventilator-associated pneumonia (VAP) together account for 22% of all hospital-acquired infections, making them the most common hospital-acquired infections. Approximately 10% of patients who require mechanical ventilation are diagnosed with VAP, and this rate has not declined over the past decade. The duration of mechanical ventilation, hospitalization, mortality, and treatment cost in ventilated patients diagnosed with VAP are substantially higher when compared with those without VAP.

The diagnosis of VAP is suspected when the patient has an infiltrate/consolidation on chest x-ray that is new or progressive, along with clinical signs of fever, leukocytosis or leukopenia, new onset or increased purulent sputum production, and worsening gas exchange. Patients with suspected VAP should be further evaluated by bronchoscope-guided bronchial sampling (bronchoalveolar lavage, protected bronchial brushing) or blind bronchial sampling (mini-bronchoalveolar lavage) for quantitative cultures. Alternatively, noninvasive sampling with endotracheal aspiration for semiquantitative cultures can be done to guide antibiotic therapy. A positive quantitative culture is defined as $\geq 10^4$ colony-forming units (CFU)/mL for bronchoalveolar lavage and $\geq 10^3$ CFU/mL for protective bronchial brushing. A negative endotracheal aspirate culture has a very strong negative predictive value.

Once VAP is suspected, empiric antibiotic(s) must be chosen. This will largely be based on the patient's risk of having resistant organisms. In general, patients in the hospital for less than 5 days are at low risk for multidrug-resistant organisms. Antibiotic coverage should include *Staphylococcus aureus* and Gram-negative bacteria. Patients who are immunocompromised or have been in the hospital for 5 days or more or who have

acute respiratory distress syndrome at the time of diagnosis are at high risk for infections with multidrug-resistant organisms. In this setting, empiric antibiotic coverage should include methicillin-resistant *Staphylococcus aureus* (MRSA) and *Pseudomonas*. Once the causative organism is identified by culture, empiric antibiotics should then be tailored to the narrowest possible spectrum to cover the organism(s). Patients with negative endotracheal aspirate cultures or patients with quantitative bronchial cultures below the diagnostic threshold should have their empiric antibiotics discontinued. Specific antibiotic treatment for 7 days is sufficient for most patients with VAP.

Attempts at VAP prevention have led to the development of a group of interventions that when bundled together seems to have a great impact when compared with any individual effort. The basic principles for VAP prevention are to (1) minimize sedation and sedation interruption daily, (2) assess readiness for extubation daily with spontaneous breathing trials, (3) maintain and improve physical conditioning by early mobility, (4) minimize pooling of secretions above the endotracheal tube cuff by using an endotracheal tube with a subglottic suction device, (5) elevate the head of the bed 30° to 45°, and (6) maintain the ventilator circuit (change only when visibly soiled or malfunctional). Adherence to these recommendations has demonstrated a significant reduction in the length of time patients require ventilator assistance, which leads to a reduction in VAP rates.

Urinary Tract Infections

The greatest risk factor for developing a urinary tract infection (UTI) is the presence of an indwelling bladder catheter. The rate of catheter-related UTI is directly related to the duration catheter placement. Therefore, the need for a urinary catheter in every patient should be evaluated daily, and catheters should be removed as soon as they are no longer indicated. Other prevention strategies include aseptic placement, maintenance of the closed drainage system, and daily urethral hygiene.

The diagnosis of postoperative UTI is traditionally made with a quantitative bacterial culture of more than 100,000 organisms/mL of urine. However, bacteriuria does not mean invasive urinary sepsis and is usually not the source of fever in postsurgical patients. In most cases, positive urinary cultures with an indwelling catheter usually clear after removal of the catheter. In the absence of a functional or anatomic obstruction to urine flow, systemic bacteremia from the urinary tract is uncommon, and a postoperative fever should not be attributed to the urinary tract even with positive urinary cultures. Surveillance for other sources of fever should be undertaken in these clinical scenarios.

Community-Acquired Infections

Skin and Soft-Tissue Infections

Common soft-tissue infections are outlined in Table 8-5. Cellulitis as manifested by blanching erythema is caused by group-A streptococci (GAS), which respond to penicillin therapy. Staphylococci may also be the cause of cellulitis, particularly if gross suppuration (pus) is present at the affected site. Suppurative lesions require local incision and drainage in addition to antibiotic therapy. Increasingly, the offending organism is community-acquired MRSA, which is particularly virulent and can cause local tissue necrosis.

TABLE 8-5 Common Soft-Tissue Infections

Infection	Etiology	Typical Organism(s)	Physical Findings	Treatment
Cellulitis	Break in skin barrier	<i>Streptococcus</i>	Warm to touch, diffuse erythema, tenderness	Systemic antibiotics and local wound care
Furuncle, carbuncle	Bacterial growth within skin glands and crypts	<i>Staphylococcus</i>	Localized induration, erythema, tenderness, swelling with purulent drainage	Incision and drainage, systemic antibiotics
Hidradenitis suppurativa	Bacterial growth within apocrine sweat glands	<i>Staphylococcus</i>	Multiple small localized subcutaneous abscesses, drainage, commonly from axilla and groin	Incision and drainage of small lesions, systemic antibiotics, large areas will require wide local excision and skin grafting
Lymphangitis	Infection within lymphatics	<i>Streptococcus</i>	Diffuse swelling and erythema of distal extremity with areas of inflamed streaks along lymphatic channels	Local wound care, systemic antibiotics, removal of any foreign body, elevation of extremity
Gangrene, necrotizing soft-tissue infections	Destruction of healthy tissue by virulent microbial enzymes	Synergistic: <i>Streptococcus</i> / <i>Staphylococcus</i> Mixed aerobic/anaerobic <i>Clostridium</i>	Necrotic skin/fascia, swelling and induration, foul-smelling discharge, crepitus with subcutaneous emphysema, frequently with toxic systemic signs and symptoms of sepsis	Radical debridement/amputation of involved tissues, aggressive local wound care with frequent debridement as necessary, parenteral broad-spectrum antibiotics

NSTIs, necrotizing soft-tissue infections.

Soft-tissue infections characterized by pathogen invasion, tissue necrosis, and systemic signs of sepsis are collectively termed necrotizing soft-tissue infections (NSTIs). Necrotizing infection can be classified on the basis of the depth of invasion (e.g., necrotizing adipositis, fasciitis, or myositis). All are surgical emergencies requiring aggressive fluid resuscitation, intravenous broad-spectrum antimicrobials, and wide surgical debridement of the necrotic tissue. Delay in recognition and treatment will lead to extensive tissue loss, limb loss, and mortality. The most characteristic finding is pain out of proportion to physical appearance. Other early clinical manifestations include edema beyond the area of erythema, skin anesthesia, epidermolysis, and skin discoloration. Bullae, crepitus, foul-smelling drainage, and dermal gangrene are late manifestations and are usually associated with systemic sepsis. Leukocytosis and hyponatremia, if present, can support clinical suspicion. Radiographic imaging (x-ray and CT) may reveal asymmetric tissue inflammation and occult soft-tissue gas. However, soft-tissue emphysema is detected only in 39% of patients, and its absence does not rule out NSTIs. Surgical exploration of the affected area is often necessary to definitively rule in or rule out NSTIs. Fournier gangrene is an eponym that specifically applies to NSTI of the genitalia and perineum. The vast majority of these infections are polymicrobial. Antibiotic coverage for these patients should include MRSA, Gram-negative organisms, and anaerobic organisms. If GAS infection is suspected, high-dose penicillin should be included. A protein synthesis inhibitor such as clindamycin is commonly used because it theoretically reduces toxin production.

Two monomicrobial NSTIs deserve specific attention: GAS infection and clostridial myonecrosis. Necrotizing streptococcal gangrene rarely occurs in surgical patients. These infections are characterized by nonblanching erythema, with blisters and frank necrosis of the skin. Nonblanching erythema indicates

subdermal thrombosis of the nutrient blood supply of the skin. Extensive surgical debridement of the affected area and a combination of high-dose penicillin and clindamycin are the appropriate treatment. A Gram stain of blister fluid or tissue obtained during the debridement is useful in differentiating this infection from other necrotizing infections of the skin and skin structures.

Clostridial myonecrosis or clostridial cellulitis are fulminant life-threatening infections characterized by tissue necrosis and rapidly advancing crepitus (gas gangrene). Either may occur as early as 1 day postoperatively or after tissue injury, most commonly from puncture wounds, and carries a high mortality rate. When *Clostridium* gas gangrene is diagnosed, immediate radical surgical debridement is necessary. Antibiotic therapy should include high-dose penicillin. Clindamycin is a reasonable alternative in patients with penicillin allergy, as is tigecycline, a glycylcycline related to tetracycline. Hyperbaric oxygen therapy to vastly increase local O₂ concentration, directly kill bacteria, and support WBC oxidative burst has also been successfully utilized as an adjunct for NSTI in general, and clostridial myonecrosis and GAS in particular, but it is not a substitute for aggressive surgical debridement. Adequate surgical debridement without primary wound closure prevents clostridial myonecrosis or cellulitis in most patients with high-risk wounds.

Tetanus

Tetanus (lockjaw) is caused by the neurotoxin produced by *Clostridium tetani* that affects the brain, spinal cord, and peripheral nerves. After an incubation period of 3 to 21 days, prodromal symptoms of restlessness and headache are followed by descending muscular spasms, beginning with masseter muscle stiffness, neck stiffness, and difficulty swallowing, and spreading to the rest of the body. Violent generalized tonic muscle spasms usually follow within 24 hours of symptom onset, culminating in acute respiratory arrest, which may require ventilator support. Autonomic nerve involvement may lead to episodic tachycardia and hypertension. The diagnosis is made clinically rather than by microbiology, because the organism is isolated in only 30% of the cases. The keystone of management is the prevention of exotoxin production by debridement and cleansing of all wounds in which devitalized, contaminated tissue is present, coupled with an immunization program. Tetanus immunoglobulin (TIG) is recommended for patients with tetanus. TIG can only help remove unbound toxin and cannot affect toxin already bound to nerve endings. It is usually given intramuscularly and infiltrated around the wound. All patients who sustain tetanus-prone wounds, as described in Table 8-6, receive tetanus prophylaxis in accordance with the recommendations of the Committee on Trauma of the American College of Surgeons, as outlined in Table 8-7. Patients with high-risk wounds who have not completed the primary three-shot series of tetanus immunization should be given TIG in addition to tetanus immunization. Tetanus in persons with a documented primary series of tetanus toxoid is exceedingly rare.

TABLE 8-6 Tetanus Risk by Wound Type

	Tetanus Prone	Nontetanus Prone
Age	>6 hr	<6 hr
Type	Crush Avulsion Extensive abrasion	Sharp/clean

Burns or frostbite		
Contaminants (soil, saliva)	Present	Absent

TABLE 8-7 Guide to Tetanus Prophylaxis in Routine Wound Management Among Adults Aged 19 to 64 Years

Characteristic	Clean, Minor Wound		All Other Wounds ^a	
	Tdap or Td ^b	TIG	Tdap or Td ^b	TIG
History of absorbed tetanus toxoid (doses)				
Unknown or <3 doses	Yes	No	Yes	Yes
≥3 doses	No ^c	No	No ^d	No

^aSuch as, but not limited to, wounds contaminated with dirt, feces, soil, and saliva; puncture wounds; avulsions; and wounds resulting from missiles, crushing, burns, and frostbite.

^bTdap (tetanus, diphtheria, pertussis) is preferred to Td (tetanus, diphtheria) for adults who have never received Tdap. Td is preferred to TT (tetanus toxoid) for adults who received Tdap previously or when Tdap is not available. If TT and TIG (tetanus immunoglobulin) are both used, TT adsorbed rather than TT for booster use only (fluid vaccine) should be used.

^cYes, if >10 years since the last tetanus toxoid-containing vaccine dose.

^dYes, if >5 years since the last tetanus toxoid-containing vaccine dose.

Adapted from Centers for Disease Control and Prevention. Preventing tetanus, diphtheria, and pertussis among adults: use of tetanus toxoid, reduced diphtheria toxoid and acellular pertussis vaccine, Recommendations of the Advisory Committee on Immunization Practices (ACIP). MMWR Recommend Rep. 2006;55(RR-17):1–33.

Breast Abscess

Breast abscess, characterized by localized severe tenderness, swelling, and redness associated with a mass, is a common staphylococcal soft-tissue infection. Risk factors for breast abscess include breast feeding, maternal age >30, first pregnancy, gestation age >41 weeks, smoking, and obesity. Development of breast abscess in a nonlactating woman should alert the physician to the possibility of an underlying malignancy. The diagnosis is made on the basis of clinical examination with confirmation by ultrasound and aspiration of purulent fluid. Antistaphylococcal antibiotics and serial ultrasound-guided aspiration should be the initial treatment option. Usually 2 to 3 serial aspirations separated by 2 to 3 days are required for complete resolution. In cases when the overlying skin is compromised or when serial aspiration fails, surgical drainage is required. Surgical drainage as the initial treatment is acceptable; however, it is associated with worse cosmetic outcome and a higher rate of mammary duct/milk fistula. Mothers who are breastfeeding should be encouraged to continue feeding or pumping even in the setting of breast infection. In patients at risk for malignancy, biopsy should be performed.

Perirectal Abscess

These abscesses result from infection within the crypts of the anorectal canal and present as a tender mass in the perianal area. Perirectal abscess can extend into the pelvis above the pelvic floor and can be fatal, especially in diabetic or immunocompromised patients. Perirectal abscesses are exquisitely tender and usually require general anesthesia to be examined and to establish adequate drainage. Antibiotic coverage is usually broad-spectrum, targeting both anaerobes and aerobes, and is necessary in patients with bacteremia and patients with

associated cellulitis. Invasive infection may result in subcutaneous tissue necrosis, which requires wide debridement for salvage.

Hand Infections

Although generally not life-threatening, hand infections may lead to severe morbidity from loss of function as a result of tissue loss, scar, and contracture. Paronychia is a staphylococcal infection of the proximal fingernail that erupts at the sulcus of the nail border. Simple drainage and hot soaks usually provide adequate therapy. Felons are deep infections of the terminal phalanx pulp space. These infections usually occur after distal phalanx-penetrating injuries and are treated by drainage. A subungual abscess is the extension of a deep paronychia and is diagnosed by fluctuance beneath the nail. Removal of the nail is usually necessary to permit adequate drainage. Neglected infections of the fingers may result in tenosynovitis, an infection that extends along the tendon sheath of the digit. Drainage requires opening the sheath along its entire length to prevent necrosis of the tendon.

Penetrating injury or spread from a contiguous fascial compartment may lead to infection in one of three deep-space compartments in the hand. A thenar space infection causes swelling and pain directly over the thenar eminence. The thumb is held in abduction to reduce pain and tendon stretch. Loss of the normal concavity as a result of tense, painful swelling of the palm is characteristic of a midpalmar space abscess. Rarely, the hypothenar space presents in a similar fashion, with swelling and painful movement. Urgent incision and drainage are required for these infections and empiric broad-spectrum antibiotics, later based on culture data, are generally continued for 10 days depending on the response to therapy.

Human bites of the hand are common, and the potential infectious nature should not be underestimated. Contamination of these wounds with polymicrobial aerobic and anaerobic oral flora contributes to invasive deep-space infections, including tenosynovitis. Copious irrigation, debridement of devitalized tissue, hand elevation, and broad-spectrum antibiotics are required to reduce the potential for infectious complications. Human bites are the only penetrating injury of the hand in which primary closure is not done. Human oral flora includes the invasive pathogen *Eikenella corrodens*, an organism that is known to suppurate along tendon sheaths, leading to extensive tissue destruction. The hand and upper extremity are often injured by animal bites as well. Debridement and irrigation are required (as for human bites), but the pathogens involved are likely to be aerobic *Pasteurella* species from both dogs and cats.

Foot Infections

Foot infections result from direct injury or, more commonly, from mechanical and metabolic derangements that occur in patients with diabetes. Trauma-related infections are best prevented by adequate wound cleansing at the time of injury. Established infections should raise concern that a retained foreign body or underlying osteomyelitis is present. All foreign bodies associated with infection require localization and removal for healing to occur. Osteomyelitis requires operative debridement and long-term antibiotics.

Foot infections in patients with diabetes are a common problem because of neuropathy, the resultant bone deformities, and the vascular compromise that occurs in this population, which leads to ischemic and pressure-related ulceration. Ulcers on the plantar aspect of the forefoot underneath a metatarsal head are typical for such pressure ulcers. A thorough examination of the infected foot should determine the extent of vascular and neurologic impairment. Plantar space infections may present with dorsal cellulitis, and all cases of

dorsal cellulitis should trigger a search for a plantar source. Osteomyelitis in a diabetic foot wound can be present even when the wound itself does not show evidence of active infection. Wounds with exposed bone or those that probe to bone are highly suspicious for underlying osteomyelitis, and they should be evaluated further. Diabetic foot infections are usually polymicrobial in nature, including *Pseudomonas*, which is highly prevalent in this patient population. Cultures of involved tissue (not just surface swabs) should be obtained, followed by initial empiric broad-spectrum antibiotic therapy, debridement, and drainage. Efforts should focus on limb salvage in these patients, because amputation is a frequent morbid consequence of these complex infections. Such efforts may require the management of concomitant vascular disease by revascularization procedures. Antibiotics alone may be insufficient to clear infection and allow tissue healing without specific wound dressings, correction of pressure points by orthotic foot wear, and/or surgical debridement and arterial inflow improvement.

Biliary Tract Infections

Biliary tract infections are usually a consequence of obstruction within the biliary tree, involving either the cystic or the common bile duct. The bacteria most commonly involved include *Escherichia coli*, *Klebsiella* spp., and *Enterococcus* spp., whereas anaerobes are not commonly encountered. In patients with previous biliary-enteric anastomosis, the likelihood of anaerobic organism involvement is increased. Antibiotics are utilized as an adjunct to surgical and/or endoscopic intervention for effective drainage and infection resolution.

Acute cholecystitis is the most common inflammatory condition in the biliary tract. It begins as an obstruction of the cystic duct by gallstone. Entrapped bacteria convert inflammation to an invasive infectious process. Increased endoluminal pressure, combined with invasive bacterial infection into the wall, may also compromise the blood supply of the gallbladder walls, resulting in ischemia, necrosis, and perforation. Prevention of these complications is best achieved by operative intervention.

Infection proximal to a common duct obstruction causes ascending cholangitis. Patients present with fulminant fever, right upper quadrant abdominal pain, and jaundice (Charcot triad); the addition of hypotension and altered mental status is known as Reynold pentad. These patients usually manifest with severe sepsis or septic shock, accompanied by hemodynamic instability, which require aggressive intravenous fluid resuscitation to maintain mean arterial pressure. Prompt common bile duct drainage, together with the administration of empiric systemic antibiotics, is imperative. The common duct can be drained by endoscopic means (endoscopic retrograde cholangiopancreatography with stone extraction and sphincterotomy of the sphincter of Oddi), percutaneous transhepatic cholangio-catheter placement, or surgical exploration of the common bile duct. Cholecystectomy should be undertaken once the patient's septic pathology has been corrected.

Acute Peritonitis

Acute peritonitis occurs when bacteria are present within the normally sterile peritoneal cavity. Primary peritonitis is spontaneous bacterial peritonitis that occurs without a breach of the gastrointestinal (GI) tract or peritoneal cavity. It is usually monomicrobial and is more commonly seen in alcoholics with ascites and in immunocompromised patients. Secondary peritonitis occurs as a result of spillage of gut organisms from the GI tract or contamination from indwelling catheters (peritoneal dialysis catheters). It is usually polymicrobial.

Peritonitis causes acute abdominal pain, usually accompanied by fever and leukocytosis. Examination of

the abdomen typically demonstrates marked tenderness with voluntary guarding and percussion tenderness. Involuntary guarding with board-like rigidity is characteristic of generalized peritonitis. An upright chest roentgenogram commonly shows pneumoperitoneum beneath a hemidiaphragm. CT is more sensitive for pneumoperitoneum, and a small amount of free air can be readily demonstrated by CT that may not be initially apparent on plain radiography (Figure 8-1).



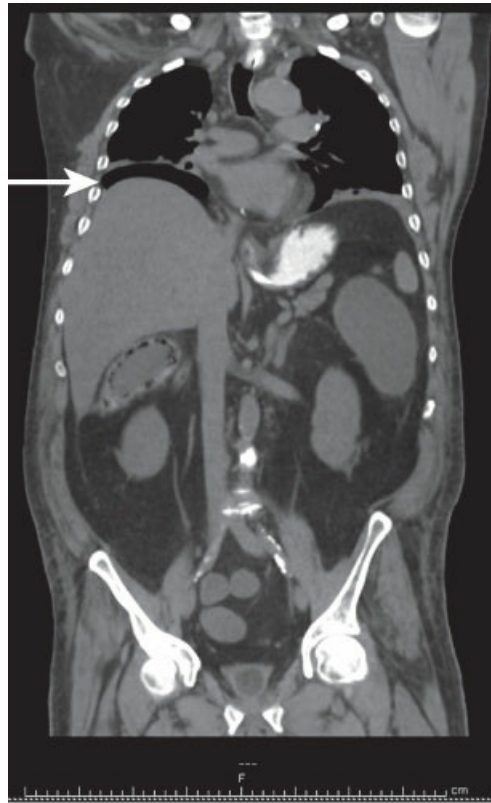

Figure 8-1 Coronal imaging of the abdomen with free intraperitoneal air under the right hemidiaphragm.

Perforated gastroduodenal ulcers usually present with acute onset abdominal pain with little or no antecedent history of abdominal discomfort. Approximately 80% of patients have pneumoperitoneum on an upright chest film. The perforation allows gastric acid, bile, as well as oral microflora to gain access to the peritoneal space. Operative repair of the perforation is usually necessary for source control. All patients with ulcer-associated perforation should be assessed for the presence of *Helicobacter pylori* infection. Perioperative antibiotic therapy to address oral aerobes and anaerobes is generally indicated for acute perforations for <24 hours. Established infection with peritonitis and abscess indicates a need for longer therapeutic antibiotics whose duration exceeds 24 hours. Importantly, perforation in patients with achlorhydria (endogenous or medication induced) should prompt empiric antifungal therapy as well.

Acute appendicitis causes localized peritoneal irritation, and appendiceal perforation commonly causes generalized peritonitis. In the absence of an appropriate operation, perforation may occur within 24 hours of symptom onset. Patients typically demonstrate the characteristic findings of acute, diffuse peritoneal irritation when the perforation is not contained, whereas a contained perforation with periappendiceal abscess formation (Figure 8-2) may induce only right lower quadrant pain and tenderness. Antibiotic therapy is directed against both aerobic (*E. coli*) and anaerobic (*Bacteroides fragilis*) enteric organisms. Treatment

depends on the hemodynamic status of the patient and the presence or absence of a localized collection that is amenable to percutaneous drainage. Patients without a localized collection should undergo an emergent operation for source control.



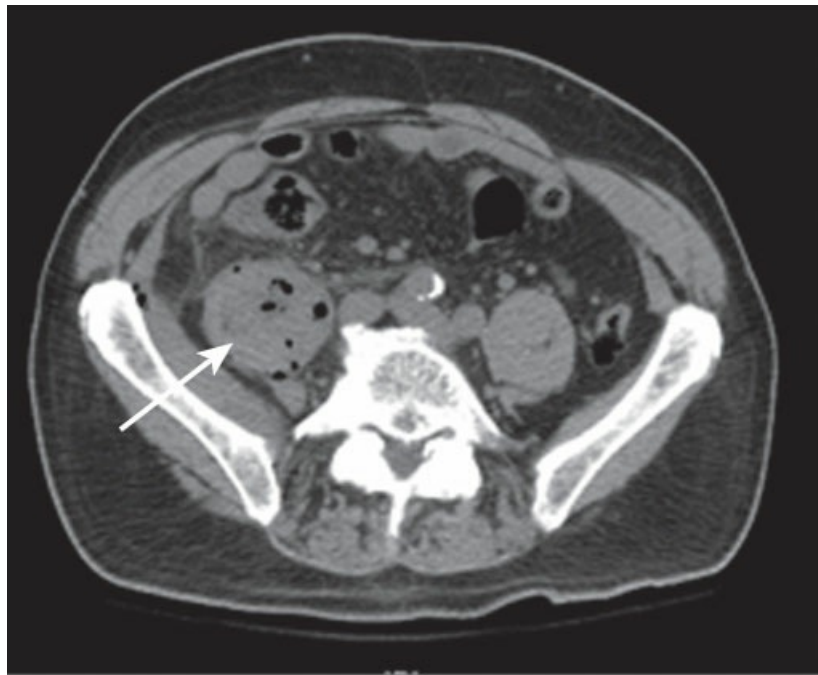

Figure 8-2 Localized psoas abscess following appendectomy for perforated, gangrenous appendicitis.

Colonic perforation with diffuse peritonitis creates the most virulent type of peritonitis, because the colonic aerobic and anaerobic flora densities are high. Patients generally demonstrate peritonitis, hemodynamic instability, and septic shock. After volume resuscitation and initiation of broad-spectrum antibiotics, surgical intervention is generally required to manage the perforation, drain purulent collections, debride nonviable tissue, and decontaminate the fecal materials. The etiology of colonic perforation may vary (ischemia, diverticulitis, perforated colon cancer, etc.). CT findings may include thickened bowel wall, mesenteric stranding, pneumatosis intestinalis, pericolic fluid collections, and pneumoperitoneum. Colon perforations usually require resection of the perforated segment and diversion of the fecal stream as part of their management. Selected patients who present with a localized perforation (including mesocolonic perforation) may be initially managed without immediate operation, provided the leak is adequately drained.

SUMMARY

The term *surgical infections* has now been expanded to encompass an entire host of disease states for which evaluation by a surgeon and potential surgical intervention are necessary. SSI is in general an infrequent event after elective surgery; however, emergent procedures with gross bacterial contamination are at a much higher risk for subsequent development of postoperative infection. Many of these will require, at the very least, opening of the surgical wound with daily local wound care. A small subset will require debridement and drainage with the adjunctive use of antibiotics. Careful surveillance of the wound is necessary in those patients at high risk for infection. Early identification and treatment will limit further complications related to ongoing

infection. Numerous strategies targeted at prevention are being employed with protocols on the basis of current evidence. Other types of surgical infections range from cellulitis to deep organ-space infections, requiring a myriad of treatment techniques ranging from oral antibiotics to incision and drainage to radical debridement to organ removal. A prompt diagnosis with rapid surgical treatment will limit morbidity and mortality in many of these diseases.

SUGGESTED READINGS

- Berrios-Torres SI, Umscheid CA, Bratzler DW, et al. Centers for Disease Control and Prevention guideline for the prevention of surgical infection, 2017. *JAMA Surg.* 2017;152(8):784–791.
- Bratzler DW, Dellinger EP, Olsen KM, et al. Clinical practice guidelines for antimicrobial prophylaxis in surgery. *Am J Health Syst Pharm.* 2013;70:195–283.
- Kalil AC, Metersky ML, Klompas M, et al. Management of adults with hospital-acquired and ventilator-associated pneumonia: 2016 Clinical Practice Guidelines by the Infectious Disease Society of America and the American Thoracic Society. *Clin Infect Dis.* 2016;63(5):e61–e111.
- Klompas M, Branson R, Eichenwald EC, et al. Strategies to prevent ventilator-associated pneumonia in acute care hospitals: 2014 update. *Infect Control Hosp Epidemiol.* 2014;35(8):916–936.
- Sawyer RG, Claridge JA, Nathens AB, et al. Trial of short-course antimicrobial therapy for intraabdominal infections. *N Engl J Med.* 2015;372(21):1996–2005.

Sample Questions

Questions

Choose the best answer for each question.

1. A 32-year-old man is seen in the emergency department 45 minutes after a motor vehicle collision. His only injury is a long linear laceration beginning on the left temporal forehead at the hairline and extending posteriorly for 10 cm. The edges are still bleeding briskly and the emergency medical technicians described a large amount of blood at the scene. He did not lose consciousness. His last tetanus booster was 4 years ago. Which of the following is required for tetanus prophylaxis in this patient?
 - A. TIG only
 - B. Nothing further at this time
 - C. Tetanus toxoid only
 - D. TIG followed by a single tetanus toxoid booster
 - E. TIG followed by three tetanus boosters
2. A 48-year-old man is being evaluated in the emergency department with fevers, chills, and abdominal pain for the past 24 hours. He has a history of hepatitis C infection following a blood transfusion 14 years ago for a large scalp laceration and orthopedic injuries sustained in a motor vehicle collision. He has not been to a physician for 5 years. He does not smoke or drink alcohol.

He takes no medications. His temperature is 39°C and vital signs are the following: blood pressure (BP) of 90/50 mm Hg, pulse of 110/minute, and respirations of 26/minute. A CT scan shows a single stone in the gallbladder that does not appear to be obstructing. The bile ducts are normal caliber and the gallbladder wall is not thickened. There is a moderate amount of fluid, mild small bowel distention, and stranding around the sigmoid colon as well as a small amount of free intraperitoneal gas around the liver. An aspirate of the peritoneal fluid shows leukocytes and mixed Gram-positive and Gram-negative bacteria on Gram stain. Laboratory values show a white blood cell count of 19,000/mm³, a total bilirubin of 1.2 mg/dL, and an alkaline phosphatase of 40 U/L. In addition to fluid resuscitation and broad-spectrum antibiotics, what is the best step in management?

- A. Laparoscopic cholecystectomy
 - B. Long-term antibiotics only
 - C. Laparotomy
 - D. Magnetic resonance cholangiopancreatography
 - E. Endoscopic retrograde cholangiopancreatography
3. A 72-year-old woman underwent an operative fixation of intertrochanteric femur fracture 7 days ago. Her urinary catheter was removed on postoperative day 5. Now, she is complaining of burning with urination and urinary urgency. Her urinalysis is positive for leukocytes and bacteria. Which of the following statement is NOT correct about this condition?
- A. The diagnosis is made with quantitative bacterial culture.
 - B. The rate of infection is unrelated to the duration of the indwelling urinary catheter.
 - C. This condition is rarely the cause of postoperative fever.
 - D. This complication adds to the cost of hospital care.
 - E. Prevention of this condition involves maintenance of the close drainage of the urinary catheter and aseptic placement.
4. A 30-year-old man is in the hospital recovering from splenectomy for a ruptured spleen sustained in a motor vehicle collision. He has otherwise been healthy and was not taking medications prior to the injury. A temperature of 102°F is noted on the second postoperative day. Vital signs are as follows: a BP of 130/80 mm Hg, a pulse of 100/minute, and a respiration rate of 18/minute. His pain is moderately controlled with morphine using patient-controlled analgesia. Breath sounds are diminished at both bases, more so on the left. His abdomen is mildly distended, soft, and tender near the incision. The incision appears to be healing without a problem. What is the most likely cause for his fever?
- A. Atelectasis and pulmonary infection
 - B. Peritonitis
 - C. UTI
 - D. Suppurative thrombophlebitis
 - E. Cardiac contusion

5. A 25-year-old man is seen in the emergency department because of a painful swollen forearm. Two days ago, he sustained a small laceration to his left forearm while clearing brush. It caused only minor discomfort until about 12 hours ago when the area around the laceration became redder and more swollen. He has otherwise been healthy. He takes no medications. His temperature is 38°C. There is a 2-cm superficial laceration on the dorsum of his left forearm with a 15-cm diameter–surrounding erythema that is quite tender. The edges of the erythema were marked, and 20 minutes later the erythema has extended 1 cm further beyond the mark. The most likely causative organism is
- A. MRSA
 - B. Group-A β -hemolytic streptococcus
 - C. *Escherichia coli*
 - D. *Streptococcus faecalis*
 - E. *Candida albicans*

Answers and Explanations

1. Answer: B

Wounds prone to the development of tetanus include those with extensive contamination with soil, deep puncture wounds from metal objects, exposure injury complicated with frostbite, and wounds >6 hours from the time of injury (see Table 8-6). Linear lacerations in general are not prone to tetanus. The extent of blood loss does not affect the need for tetanus booster administration. The patient last received tetanus toxoid <5 years ago, so nothing further is required. For more information on this topic, please see the section on Tetanus.

2. Answer: C

This patient has secondary peritonitis. This usually involves perforation of a hollow viscus and thus involves contamination of the peritoneal cavity with multiple organisms. Gram stain and culture of the peritoneal fluid usually shows a single organism in patients with primary peritonitis, and this can be treated with antibiotics without surgical intervention. In this scenario, the CT scan shows stranding around the sigmoid and fluid and evidence of free air suggestive of a diverticulitis with fecal peritonitis. Laparotomy with washout and correction of underlying cause is indicated. Patients with underlying liver disease are prone to gallstones and are a common finding. There is no evidence of common bile duct obstruction that warrants further investigation because the alkaline phosphatase is normal. For more information on this topic, please see the section on Acute Peritonitis.

3. Answer: B

The rate of catheter-related infection is directly related to the duration of the urinary catheter being in place. The diagnosis of UTI is usually made with a quantitative bacteria culture of more than 100,000 organisms/mL urine. UTI is rarely the cause of postoperative fever. UTI adds to the cost of care for hospitalized patients, and prevention requires aseptic placement and maintenance of a closed drainage system. For more information on this topic, please see the section on Urinary Tract Infections.

4. Answer: A

Early postoperative fever is usually the result of atelectasis and subsequent pulmonary infection (see Table 8-4). In this scenario, because of the close proximity of the left hemidiaphragm to the spleen, an infiltrate in the left lower lobe of the lung is a high probability. An adequately drained urinary tract in a young person seldom gives a high fever this early in the postoperative period. Although peritonitis from injury to a surrounding structure during the splenectomy (i.e., pancreas, stomach, or bowel) is a possibility, it is much less likely than a pulmonary source. Cardiac contusion does not elicit a febrile response. For more information on this topic, please see the section on Postoperative Fever.

5. Answer: B

Although cellulitis may be caused by any organism, the most likely early organism would be group-A β -hemolytic streptococcus. MRSA more commonly causes local inflammation and pus formation. The other three species are rarely isolated from skin infections but are more commonly seen in infections involving the GI tract. For more information on this topic, please see the sections on Urinary Tract Infections and on Skin and Soft-Tissue Infections.

Trauma

H. Scott Bjerke, Felix Lui, Areti Tillou, and Frederick A. Luchette

OVERVIEW AND EPIDEMIOLOGY

Unintentional injury remains the leading cause of death in the United States for individuals aged 1 to 44 years and is the third cause of mortality after the first year of life. In 2016, 38,000 occupants of a vehicle died as the result of a collision; deaths from firearms totaled an additional 38,000. It is estimated that there are over 30 million nonfatal injuries annually in America. As a result of improvements in care, these fatality rates are less than in the past. Some of the advances that have allowed for reduced morbidity and mortality rates include computed tomography (CT) and magnetic resonance imaging (MRI), minimally invasive surgical and interventional techniques, abbreviated operations, and regionalization of trauma care.

INITIAL ASSESSMENT

The Advanced Trauma Life Support (ATLS) course teaches the gold standard for providing the initial care of injured patients. It offers an invaluable framework for prioritizing the management of the patient focusing on (1) primary survey, (2) resuscitation, (3) secondary survey, and (4) definitive care.

Primary Survey

The primary survey is focused on identification and immediate treatment of life-threatening injuries while initiating resuscitation. It is described by the acronym ABCDE. The **A**irway is assessed for patency and stability. Next, **B**reathing and **C**irculation are examined. **D**isability is determined by overall assessment of the neurologic status. Finally, **E**xposure is a complete examination of the entire skin for less obvious injury and/or hemorrhage. Injuries identified at each step are treated before moving on to the next.

Airway

If a patient lacks a patent airway, respiratory gas exchange cannot occur and death becomes imminent. Airway patency can be simply assessed by asking the patient to speak. Normal voice and speech indicate patent airway and intact cognition. Stridor, hoarseness, and pain when speaking as well as cyanosis, agitation, and tachypnea are signs of possible airway injury. Complex facial fractures, massive tissue disruption above the nipples, oropharyngeal swelling, and blood in the oropharynx may quickly obstruct the airway and should prompt intervention to stabilize the airway.

Tipping the chin upward (chin lift) or pulling the mandible anteriorly (jaw thrust) while maintaining c-spine immobilization are two simple maneuvers that may reopen the airway and assure oxygenation and ventilation. In the obtunded patient, the tongue will partially or completely obstruct the glottis and insertion of a nasal or oral airway will promptly reestablish a patent airway. Nasopharyngeal devices are better tolerated in the conscious patient but should not be used in the presence of midface injuries. The most definitive way to secure the airway is with endotracheal intubation. This procedure requires skill and experience and involves passing a tube with an inflatable cuff through the mouth and vocal cords into the trachea.

If the glottis cannot be intubated via the oral route, a surgical airway must be performed. This can be achieved by placing a cricothyroidotomy or large-bore needle. Figure 9-1 illustrates the incision used for an open cricothyroidotomy. Once the cricothyroid membrane is opened, a 6-French or smaller endotracheal tube is placed directly into the trachea. The needle cricothyroidotomy is quicker to perform than the open approach. A large-bore (16 to 18 gauge) intravenous catheter is passed directly through the cricothyroid membrane.

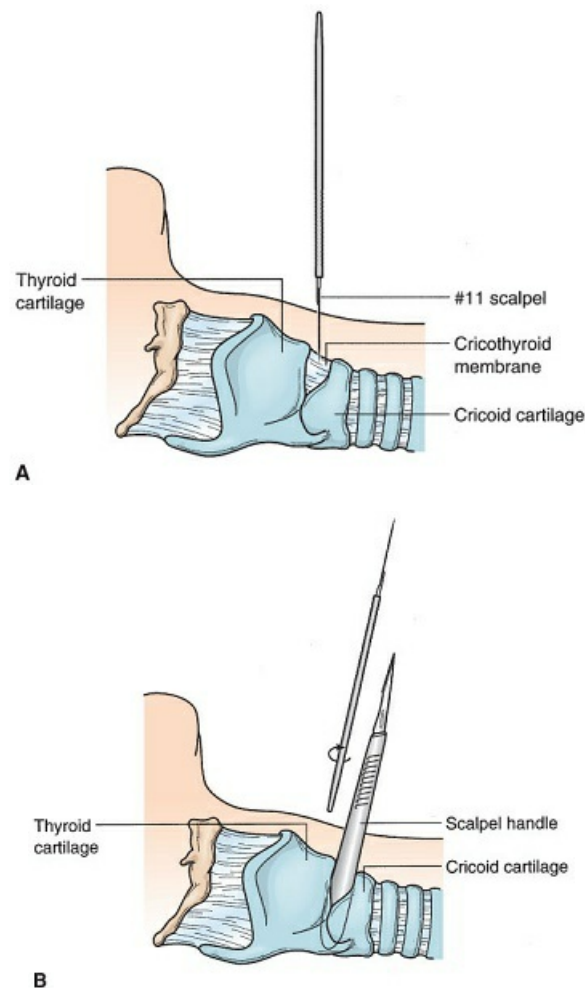

Figure 9-1 Open cricothyroidotomy. **A**, A 2-cm transverse incision is made through the skin, subcutaneous tissues, and cricothyroid membrane. **B**, After the cricothyroid membrane is incised, the handle of the scalpel is inserted and rotated 90° to facilitate insertion of a size 6 cuffed endotracheal tube.

Breathing

Breathing is assessed by inspecting the chest for symmetric movement and auscultating for breath sounds. Cyanosis and poor oxygen saturation despite the presence of an airway may indicate poor ventilation. A tension pneumothorax results from a lung injury. Air from the lung enters the pleural space, and the intrapleural pressure increases with each respiration. As the pressure rises, the mediastinal structures shift to the contralateral side and impede venous blood return to the heart. This results in a decrease in cardiac output and shock. The diagnosis of a tension pneumothorax is made on physical examination. The triad of absent breath sounds, shock, and muffled heart sounds confirm the diagnosis. Immediate treatment is directed at decompressing the intrapleural hypertension. This is accomplished by either placing a large-bore angiocath into the second intercostal space at the midclavicular line or inserting a chest tube at the anterior axillary line in the fourth or fifth intercostal space.

Circulation

The evaluation of the circulation focuses on prompt recognition and reversal of shock through intervention and resuscitation. Shock is defined as inadequate tissue perfusion resulting in anaerobic metabolism, and prolonged tissue hypoxia causes organ dysfunction, irreversible tissue damage, and eventually death. Tachycardia, tachypnea, hypotension, mental status change, agitation, anxiety, and oliguria are common signs and symptoms of shock. Additional signs include cool, clammy, or cyanotic skin, and diminished peripheral pulses.

The most common cause of shock after injury is hemorrhage. Treatment involves restoration of circulating blood volume, initially with an isotonic crystalloid solution such as lactated Ringer's normal saline or plasmalyte. In severe shock, transfusion of blood products in a 1:1:1 ratio including packed red blood cells, plasma, and platelets (massive transfusion protocol) should be initiated. The severity of hemorrhagic shock is classified according to the percentage of circulating blood volume loss (Table 9-1). Although most external bleeding from traumatic wounds can be controlled temporarily with direct pressure or a tourniquet, intrathoracic or intra-abdominal hemorrhage may require more invasive measures such as tube thoracostomy, surgical intervention, or angiography with embolization. Other less common causes of shock include cardiogenic (tension pneumothorax and cardiac tamponade), obstructive, and neurogenic (spinal cord injury).

TABLE 9-1 Classification of Hemorrhage

	Class I	Class II	Class III	Class IV
Blood loss (mL) 70-kg person	<750	750–1,500	1,500–2,000	>2,000
Blood volume loss (%)	<15	15–30	30–40	>40
Heart rate (beats/min)	<100	>100	>120	>140
Blood pressure	Normal	Normal	Decreased	Decreased
Pulse pressure	Normal	Decreased	Decreased	Decreased
Respiratory rate (breaths/min)	14–20	20–30	30–40	>35
Urine output (mL/hr)	>30	20–30	5–15	Negligible

Capillary refill(s)	Normal	>2	>2	>2
Mental status	Slight anxiety	Mild anxiety	Anxious/confused	Confused/lethargic
Fluid management	Crystalloid	Crystalloid	Crystalloid and blood	Crystalloid and blood

Disability

A quick assessment of neurologic function provides a measure of disability. The Glasgow Coma Scale (GCS) score, based on the patient's best verbal, motor, and eye-opening response, is calculated and can help guide subsequent evaluation and treatment (Table 9-2).

TABLE 9-2 Glasgow Coma Scale

Assessment Area	Score
Eye Opening (E)	
Spontaneous	4
To speech	3
To pain	2
None	1
Motor Response (M)	
Obeys commands	6
Localizes pain	5
Withdraws to pain	4
Decorticate posturing (abnormal flexion)	3
Decerebrate posturing (abnormal extension)	2
None (flaccid)	1
Verbal Response (V)	
Oriented	5
Confused conversation	4
Inappropriate words	3
Incomprehensible sounds	2
None	1

GCS score = E + M + V; best = 15, worst = 3.

Exposure

The last step in the primary survey is removal of all clothing to allow a complete head-to-toe examination for injury or bleeding. Removing wet and contaminated clothing is also important to prevent hypothermia and toxicity. Once completed, the patient should be covered with warm linens and/or heating devices to prevent hypothermia, which will exacerbate coagulopathy and worsen acidosis.

Secondary Survey

The purpose of the secondary survey is to identify and treat additional injuries not recognized during the primary survey; it includes a comprehensive physical examination, and where possible, a medical history including allergies, last meal, tetanus immunization status, and medications.

A nasogastric tube (NG) should be placed to relieve gastric distension. The tube should not be placed when there is a basilar skull fracture or extensive facial fractures. A urinary catheter is a useful adjunct to monitor urine output. Blood at the penile meatus or a disruption of the pubic symphysis, which is seen with an open book pelvic fracture, are signs of urethral transection. If present, retrograde urethrography (RUG) should be performed to assess the integrity of the urethra. In the event of a urethral disruption, suprapubic catheterization should be performed.

Adjunctive Studies and Definitive Care

The results of the primary and secondary surveys determine the need for further diagnostic studies. Radiographs of the chest, cervical spine, and pelvis during the secondary survey assist with the identification of potentially life-threatening injuries. Ultrasonography is typically performed as an adjunct to the primary survey in an effort to detect hemorrhage in the abdomen and pericardium. In the hemodynamically stable patient, CT scans of various body regions are more sensitive and specific for identification of other injuries.

Subsequent sections of this chapter discuss diagnosis and management of specific injuries.

HEAD INJURY

Head injuries are the leading cause of trauma-related mortality and long-term disability. Although primary injury to the brain (incurred at the moment of impact) is difficult to treat, propagation of the injury (secondary injury) can be prevented or limited with proper treatment. Hypotension is the most common cause of secondary brain injury.

Anatomy and Physiology

Anatomic features contribute to certain patterns of injury to the head. Lacerations are common injuries that may involve the skin, subcutaneous fat, and galea aponeurotica. Blunt force may also result in a contusion and/or hematoma of the scalp without violation of the skin. Blood vessels held securely by the subcutaneous connective tissue cannot retract when severed and result in significant hemorrhage. In addition, muscles attached to the galea aponeurotica contract in opposite directions, which may hold the wound and vessel lumen open and increase bleeding.

Within the cranium, the dura mater is a thick, dense fibrous layer that encloses the brain and spinal cord. It forms the dural venous sinuses, diaphragm sellae, falx cerebri, falx cerebelli, and tentorium cerebelli. Cerebral venous blood flows into the dural sinuses through bridging veins, which can be torn when blunt force is applied to the head, resulting in a subdural hemorrhage. The meningeal artery lies between the skull and the dura. Fractures of the temporal and parietal bones of the cranial vault can lacerate these arteries and cause an epidural hematoma. The vascular pia directly covers the brain. Injuries to the blood vessels of the pia as well as the underlying brain can cause subarachnoid hemorrhage or intraparenchymal contusion.

The skull and vertebral bodies of the spine function as a rigid, bony case, which contains the spinal cord, cerebrospinal fluid (CSF), and blood. Increased intracranial pressure (ICP) due to bleeding or edema can alter the cerebral blood flow (CBF) or compress the brain and adjacent structures. Because the volume within the skull is fixed, any change in the volume of one of the three tissues may elevate the ICP. When the ICP exceeds 20 mm Hg, CBF may be reduced and cause ischemia.

Besides ICP, CBF is affected by cerebral vascular resistance (CVR) and cerebral perfusion pressure (CPP). CPP is the difference between the mean arterial pressure (MAP) and ICP. As flow (Q) = change in pressure (ΔP)/resistance (r), $CBF = CPP/CVR$. Under normal circumstances, CBF remains constant over a wide range of CPP by alterations in vascular resistance known as autoregulation, which is impaired or lost after brain injury. As ICP rises, the cardiovascular system maintains CPP by increasing the MAP. This early response to increased ICP is also associated with bradycardia and a decreased respiratory rate, known as the Cushing reflex. Continued elevation of the ICP will eventually result in herniation and brain death.

The tentorium cerebelli is a stiff and unyielding membrane dividing the hemispheres from the cerebellum. The brain stem also passes through this tentorium. Any increased pressure within the cranium pushes the brain past the tentorium and compresses adjacent structures, such as the oculomotor nerve, resulting in dilated and immobile (fixed) ipsilateral pupil. As the ICP continues to increase, herniation progresses, resulting in the corticospinal (pyramidal) tract in the cerebral peduncle being compressed. This results in contralateral spastic weakness and a positive Babinski sign. With further increase in the ICP, the brain stem is compressed against the tentorium, causing dysfunction of the cardiorespiratory centers in the medulla. The associated hypertension and bradycardia that follow usually signal impending brain herniation.

Clinical Evaluation

Assessment of the neurologic system begins during the primary survey and includes pertinent injury details such as loss of consciousness, seizure activity, postinjury alertness, and extremity motor function. A complete neurologic examination focuses on the level of consciousness, pupillary function, sensation, and presence of lateralizing extremity weakness. The assessment is frequently repeated to detect and document changes. It should be noted that hypotension in patients with head injury indicates blood loss until proven otherwise and should not be attributed to the brain injury.

The GCS score is a widely accepted and reproducible method to quantify a patient's neurologic examination (see Table 9-1). It assigns scores between 3 (worst possible) and 15 (normal) for eye opening (E), verbal response (V), and motor response (M). The score quantitates the severity of the head injury and can be used as a prognostic indicator of outcome. Scores of 3 or 4 are associated with combined mortality or vegetative state nearing 97%. Mortality rates approach 65% with a score of 5 or 6 and 28% with a score of 7 or 8. Multiple factors unrelated to the head injury may also affect the GCS score, such as sedatives, shock, alcohol consumption, and recreational drug use.

Other signs of a head injury are identified during the secondary survey. Scalp lacerations may be obvious but may also be hidden in the hair. Bony step-offs, indicative of a skull fracture, may be palpated. Periorbital ecchymoses (raccoon eyes), perimastoid ecchymosis (Battle's sign), hemotympanum, and leakage of CSF from the nose (rhinorrhea) or ear (otorrhea) are all signs of a basilar skull fracture.

Intracranial injury is diagnosed by obtaining a noncontrast CT (Figures 9-2 to 9-4). This imaging

modality allows localization of both extra-axial hemorrhage, brain swelling, midline shift, hydrocephalus, and skull fractures. Although recognizing a skull fracture is important, diagnosing the underlying brain injury is more consequential. Brain injuries can occur with or without skull fractures and vice versa. A concomitant injury to the cervical spine occurs in as many as 15% of patients with a head injury. Thus, imaging of the cervical spine should be done at the time of CT scan of the brain.

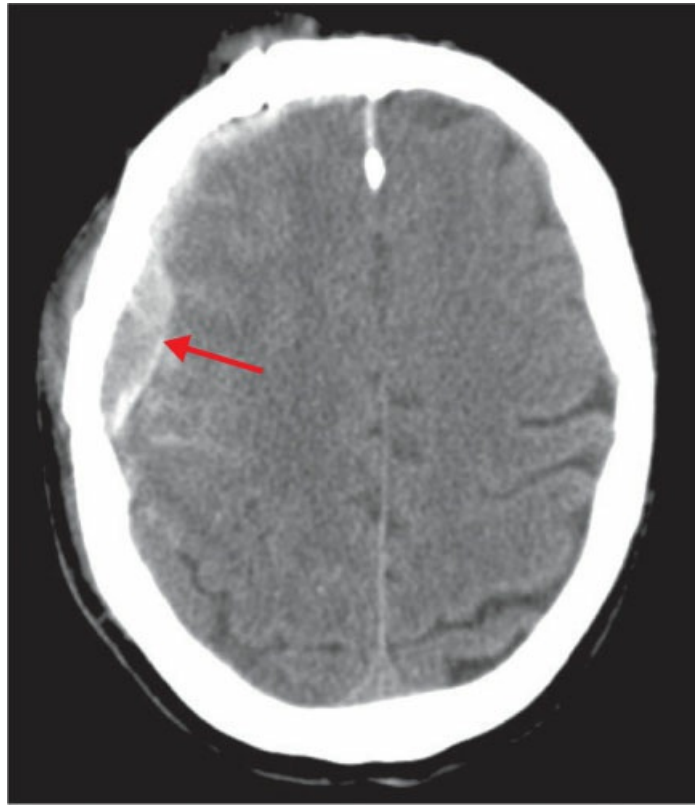

Figure 9-2 Epidural hematoma. A convex or lens-shaped (*arrow*) collection of blood is typical.

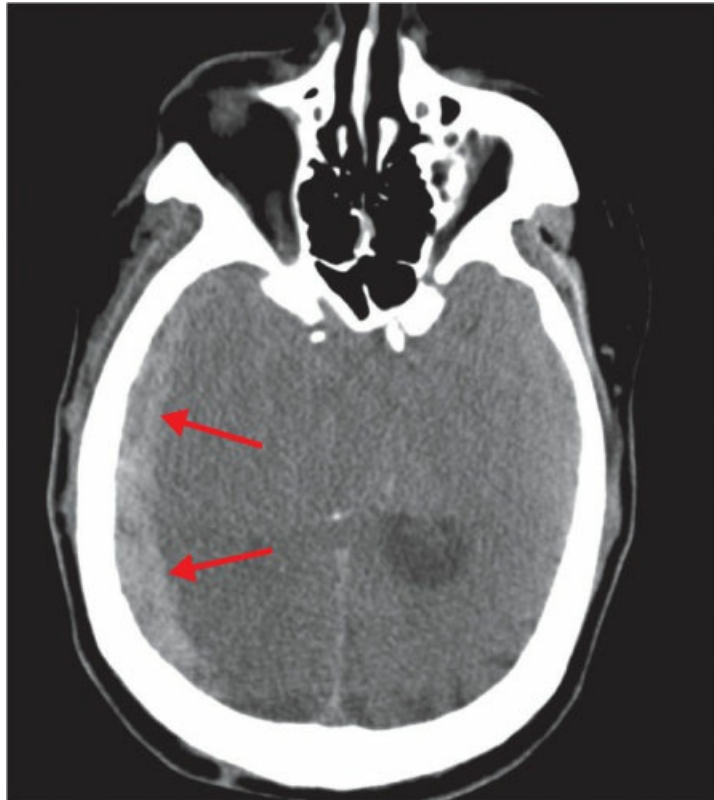

Figure 9-3 Acute subdural hemorrhage. High-density blood is present in a crescentic or concave shape (*arrows*) along the right cerebral hemisphere.

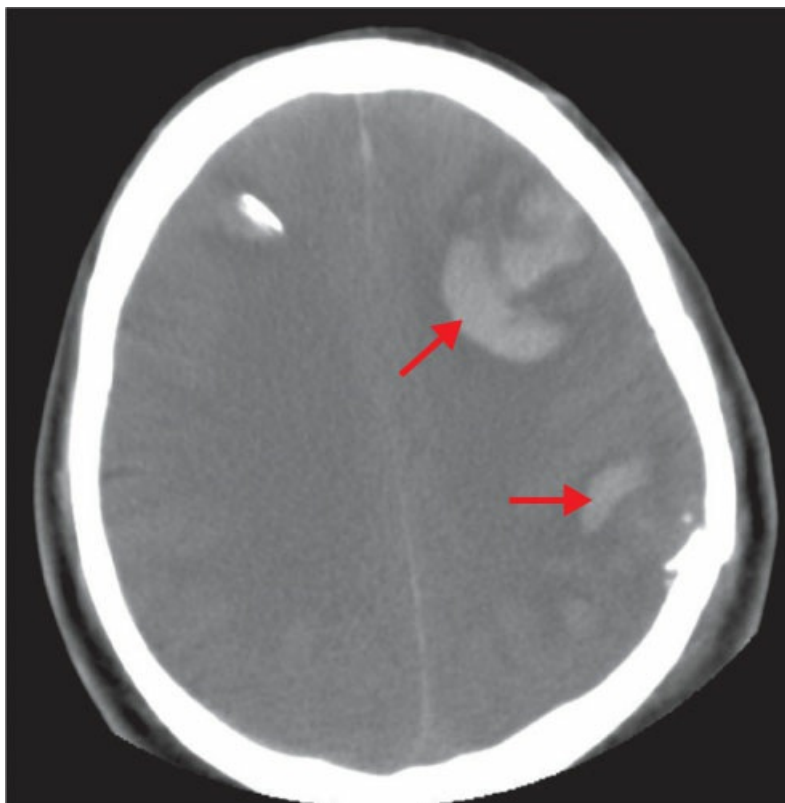

Figure 9-4 Traumatic subarachnoid hemorrhage with intraparenchymal cerebral contusions. Multiple foci of

acute hemorrhage (*arrows*) are noted within the left cerebral hemisphere.

Management of Head Injuries

Management of head injuries should focus on minimizing increases in the ICP, which may also result in secondary brain injury.

A ventricular catheter placed into the lateral ventricle of the brain through a burr hole allows continuous ICP monitoring as well as drainage of CSF to reduce ICP. A pressure monitor can also be placed within the subarachnoid space when drainage is not desired or when the ventricles cannot be cannulated. Other monitoring techniques involve placement of a fiberoptic transducer into the epidural space, subdural space, or lateral ventricle as well as the use of probes that detect tissue oxygen levels in the brain tissue, often in combination with ICP monitoring.

Additional interventions to limit ICP include maintaining the neck in a neutral position, head elevation, sedation, hypertonic saline, intravenous fluid limitation, and mannitol. Sedation reduces posturing and combative behavior as well as the metabolic demand of brain tissue. Moderate hyperventilation to a PaCO₂ of 32 to 35 mm Hg transiently lowers ICP without causing cerebral ischemia but is only used when there is an acute increase in the ICP.

Intravenous fluids are administered judiciously to ensure adequate cardiac output. Mannitol is a free-radical scavenger and osmotic diuretic that effectively reduces brain swelling and lowers ICP. However, it may cause hypotension in patients with occult hemorrhage. Hypertonic saline solutions may be administered intravenously to decrease brain swelling and maintain euvolemia. Patients with a head injury should be closely observed for seizures and treated appropriately with anticonvulsants and antiepileptic medications when seizures occur.

Operative management of a traumatic brain injury continues to evolve. Epidural hematomas generally require surgical evacuation when large or associated with decreasing mental status. Prognosis is very good when treatment is prompt. Subdural hematomas that cause a significant mass effect also require emergent evacuation, but prognosis is more guarded and outcome is based on the amount of brain injury to the underlying parenchyma. Subarachnoid hemorrhage and DAI are typically managed nonoperatively because of the risk of injuring the underlying brain parenchyma. Prognosis is variable and is dependent on the severity of injury. Recovery can take months or years.

Finally, even with isolated head injuries, the body as a whole must be supported. Early enteral nutrition is an important adjunct once the initial resuscitation of a brain-injured patient has concluded. The best possible outcome from brain injury is achieved with attention to control of ICP while supporting the metabolic demands of the whole body.

INJURIES OF THE SPINE AND SPINAL CORD

Blunt force trauma to the torso frequently results in injury to the vertebral column and may occur with or without overt neurologic compromise at the time of initial presentation. Since the cervical spine is the most frequent site of spinal injury, immobilization with a hard collar is warranted to protect against further injury until the spine can be evaluated by standard protocols usually including clinical evaluation and radiologic

imaging. The use of long backboards in the past for thoracic and lumbar spinal “protection” is no longer practiced because of the high incidence of pressure injury (decubitus ulcer) as a result of prolonged immobilization on a long backboard.

The internal spinal canal space is wide in the higher spine but has more soft tissue elements packed in its confines. The canal narrows as it traverses down but the volume of nerve occupying that space decreases as nerve roots exit, making the lower cervical and highest upper thoracic canal the most likely to have spinal cord injury even without bony fracture present. The thoracic spinal column is stabilized and buttressed by the ribs, making it far less mobile and reducing the probability of injury. Approximately 15% of injuries occur at the thoraco-lumbar junction because of the transition from stabilized, inflexible thoracic spine to the more flexible lumbar spinal elements. In adults, the spinal cord ends at the level of the first lumbar vertebral body becoming the cauda equina. The cauda equina is more mobile and has a larger space to occupy in the lumbar vertebral ring. Thus, it is less likely to be injured with fractures involving the distal lumbar vertebral bodies.

Fracture of a vertebral body may not initially present with neurologic deficits because of intoxication, altered mental status, or coma with paralysis. A patient may sustain a bony fracture, dislocation, ligamentous injury, or even spinal cord injury without any radiographic abnormality (SCIWORA). These injuries should initially be maintained in spine precautions until it is determined that the injury is stable or unstable. Any life-threatening injuries should be addressed first while the spine is protected from movement. This includes the use of cervical collar. A moderate or severe head injury eliminates a physical examination of the cervical spine. Thus, a cervical collar should be maintained until the spine surgeon has determined that it can be removed.

The flexible and relatively exposed cervical spine is usually the most frequent site of injury to the spinal column after blunt trauma. Fractures of a cervical vertebral body account for approximately 50% of all spinal injuries. In adults, the most common level of injury is the fifth cervical vertebra. In contrast, the pediatric (under 8 years) spine is most commonly injured at the second or third cervical vertebral level. Since the phrenic nerve is composed of fibers originating from the C3 to C5 spinal nerves, it is more common to see impaired diaphragmatic function in children with a cervical spine injury when compared with adults. Blunt injury to the spinal column and spinal cord may occur with flexion, extension, rotation, or axial loading. Shallow-water-diving injuries frequently result in permanent paralysis in young adults because of fractures from axial loading on the cervical spine. In adults, the proximal spinal cord (C1 to C4) only occupies 50% of the spinal canal space. It is important to remember that a patient with an unstable injury involving the proximal cervical spine may not have a cord injury initially until such interventions as intubation when the spine is not stabilized, allowing the unstable spine injury to be displaced, injury the cord. Symptoms and clinical findings after a penetrating injury to the bony spine or spinal cord will typically have obvious signs of an injury. Delayed presentation of neurologic findings is rare after penetrating injury and may be the result of a contusive force without direct injury to the cord. Patients involved with high-energy blunt force that results in a cervical fracture may have another noncontiguous fracture of the spinal column. The reported incidence ranges from 5% to 30%.

Like head injury, spinal nerve injury consists of primary and secondary injury. Primary injury occurs at the time of traumatic event but secondary injury is a delayed injury occurring as a result of ischemia due to hypotension and hypoxia. The incidence of primary injury can be decreased by improvements in the design of seatbelts and airbags as well as injury prevention programs that develop over years. In contrast, secondary

injury is determined by the level of care provided at the accident scene, during transport and on presentation at the hospital. The incidence of secondary injury is reduced by timely and appropriate care provided by EMS, nurses, and physicians early in the care of injured patient. Reduction of unnecessary motion, maintaining adequate perfusion pressure, and oxygenation are simple first steps to reduce secondary injury during the prehospital and early phases of care.

Initial evaluation of an injury to the spinal cord is classified as partial or complete. A partial injury may deteriorate into a complete injury over time. In contrast, a complete injury presenting with no motor or sensory function below the injury site rarely improves with time unless proper care protocols are initiated and maintained early. During the secondary survey, the physical examination includes palpation of the entire spine looking for swelling, a mass, crepitus, tenderness, or deformity. Gross motor and sensory function should be assessed using light touch or pin prick. In the awake patient, it is recommended that the exam start by evaluating the nerve roots distal to the obvious level of injury and then move cephalad. Beginning the examination at the insensate level and moving to the level of sensation allows for a precise diagnosis of the level of injury. Key sensory dermatome levels include C5 at the deltoid, T4 at the nipple, and T10 at the umbilicus. If possible, reflexes and motor function should be assessed for strength and symmetry. Extremity muscle groups are innervated by identifiable spinal segments, making it possible to pinpoint the precise level of cord injury (Table 9-3).

TABLE 9-3 Segmental Motor Innervation by the Spinal Cord

Motor Function	Muscle Groups	Spinal Cord Segments
Shoulder extension	Deltoid	C5
Elbow flexion	Biceps brachii, brachialis	C5, C6
Wrist extension	Extensor carpi radialis longus and brevis	C6, C7
Elbow extension	Triceps brachii	C7, C8
Finger flexion	Flexor digitorum profundus and superficialis	C8
Finger abduction/adduction	Interossei	C8, T1
Thigh adduction	Adductor longus and brevis	L2, L3
Knee extension	Quadriceps	L3, L4
Ankle dorsiflexion	Tibialis anterior	L4, L5
First toe extension	Extensor hallucis longus	L5, S1
Ankle plantar flexion	Gastrocnemius, soleus	S1, S2

Injuries at the level of C5 and above may also result in phrenic nerve dysfunction manifest by abdominal breathing, inability to inhale deeply, and progressive respiratory insufficiency. As noted previously, the phrenic nerve originates in the C3, C4, and C5 nerve roots off the cervical spine. Patients exhibiting this constellation of respiratory symptoms should be evaluated for early orotracheal intubation during the primary survey.

Injuries to the cervical spine, and occasionally the upper thoracic spine, also disrupt the sympathetic chain, resulting in neurogenic or spinal shock due to the loss of precapillary sphincter tone. Loss of peripheral

sympathetic tone from the injury coupled with intact parasympathetic tone result in vasodilation causing hypotension. The blood volume of a 70-kg adult is 5 L, but with neurogenic shock it can increase to 15 L and result in hypotension, ischemia, and peripheral organ damage. Initial supportive treatment consists of fluid resuscitation to increase the blood volume. If signs of ischemia persist, addition of vasopressors to support perfusion should be considered. Normally hypotension in trauma patients is considered blood loss till proven otherwise, but proximal spinal cord injuries can result in hypotension in the absence of hemorrhage. Hypotension without a tachycardic response is often the best sign to differentiate hypotension due to neurogenic shock from that of hemorrhagic shock. The classic presentation of neurogenic shock includes tetraplegia, hypotension, bradycardia, and warm extremities. In contrast, the manifestation of hemorrhagic shock includes pale, cool extremities and tachycardia.

When the initial and subsequent treatment is optimized, an incomplete cord injury has a better prognosis for partial or complete recovery. Incomplete cord injuries include central cord syndrome, anterior cord syndrome, and Brown-Sequard syndrome (cord hemi-transection). Central cord syndrome is the most common presenting with weakness in the upper extremities compared with the lower extremities as a result of cord injury due to cervical hyperextension in the presence of preexisting canal stenosis. It is more common in older adults with osteoarthritis that produces stenosis of the cervical spine.

Nerve injury without cervical or thoracic bony fracture may occur but is more often seen in children or the elderly and is SCIWORA. This is usually a result of ligamentous injury or hyperextension injury resulting in cord contusion or stretch. Central cord syndrome is an adult variant of SCIWORA. The concept of SCIWORA was developed before the widespread availability of CT or MRI when plain radiographs of the spinal column was the standard. Plain films of the spinal column can miss up to 20% of bony injuries, especially in the lower cervical and upper thoracic regions. Many patients thought initially to have SCIWORA will have evidence of injury on multibit CT or MRI. CT of the cervical spine is now considered the “gold standard” for imaging of the spine. Three-dimensional reconstruction of the spinal column also increases the diagnostic yield and can be done without increasing the original radiation dose.

Assessment of ligamentous injury, spinal cord contusion, epidural hematoma, and herniated discs is usually performed with MRI. This imaging equipment requires a hemodynamically stable and cooperative patient. The additional information provided by MRI will add in treatment and management, which improve overall outcome.

Clearance of the cervical spine can be achieved during the secondary survey but should be delayed in the unstable patient. Established protocols (Nexus, Canadian C-spine Rule) allow reliable evaluation of the cervical spine for injury and safely remove the cervical collar without the need for any imaging. These protocols require an awake patient free of drugs, alcohol, or pain medication who can follow commands and has no cervical pain or limitation of motion. Any patient who does not meet these criteria must have the neck remain immobilized until further evaluation can be completed. Any noncompliant patient who demands removal of a protective collar must be warned of the risks of paralysis as a potential result of removing the collar.

THORACIC INJURY

Thoracic trauma accounts for approximately 25% of trauma-related deaths and follows traumatic brain injury as the second most common cause of death after injury. Life-threatening chest injuries may be fatal if not promptly diagnosed and treated. They include tension pneumothorax, open pneumothorax, cardiac tamponade, massive hemothorax, and flail chest. The majority of thoracic injuries can be treated by relatively simple maneuvers such as establishment of a definitive airway or tube thoracostomy. Thus, only 10% to 15% of thoracic injuries require formal operative intervention by median sternotomy or thoracotomy. The principles of ATLS provide a stepwise framework for diagnosing life-threatening injuries and those that potentially may cause later morbidity and mortality if diagnosis is significantly delayed.

Life-Threatening Injuries Detected during Primary Survey

Tension pneumothorax results when gas builds up under pressure within the pleural cavity. It may occur after either blunt or penetrating thoracic trauma. Open pneumothorax occurs in the setting of a penetrating injury to the thorax when the chest wall wound remains patent. This allows air to preferentially enter through the chest wall defect rather than the trachea, resulting in collapse of the underlying lung. Clinically, the passage of air through the chest wound results in an audible “sucking” sound. Respiratory failure may occur as the work of breathing increases because air flow via the wound may prevent generation of adequate negative inspiratory force to entrain air via the tracheobronchial tree. Open pneumothorax should be promptly treated by placing a partially occlusive dressing over the thoracic wound and securing it to the skin with tape on three sides. This creates a one-way valve that allows egress of accumulated pleural gas during exhalation, but prevents inflow from the atmosphere during inhalation. The result is an improvement in gas exchange. In effect, this maneuver converts an open pneumothorax into a simple pneumothorax. Once the patient’s condition is stabilized, a chest tube should be inserted through a separate incision to allow for complete reexpansion of the lung. Operative surgical debridement and closure of the thoracic wound may be required.

Cardiac tamponade is an immediately life-threatening event that may occur in the setting of penetrating or blunt precordial injury. The most common scenario is a stab wound left of the sternal border with a laceration of the right ventricle. Blood escaping from the heart accumulates within the nondistensible pericardial space, resulting in compromise of right ventricular relaxation during diastole and tamponade. The clinical picture of muffled heart sounds, jugular venous distension, and hypotension (Beck’s triad) in a patient with a penetrating wound to the precordium is the classic presentation for cardiac tamponade. Other physical findings may include Kussmaul’s sign (increasing jugular venous distension with inspiration), and pulsus paradoxus (drop in systolic blood pressure ≥ 10 mm Hg during inspiration). However, these findings are quite variable, and their absence does not preclude the presence of tamponade. Diagnosis is confirmed by ultrasound, usually bedside focused assessment with sonography in trauma (FAST), which is the diagnostic test for hemopericardium and tamponade (Figure 9-5). Treatment of tamponade is based on judicious volume resuscitation to increase cardiac output, and immediate surgical decompression to release the tamponade and repair the underlying cardiac injury. In patients with cardiac tamponade who deteriorate or experience cardiac arrest in the resuscitation area, prompt emergency department (ED) resuscitative thoracotomy should be performed. Pericardiocentesis should only be considered in situations where resuscitative thoracotomy is not an option because of lack of experienced surgeons or equipment though salvage rates are extremely low using this temporizing intervention.

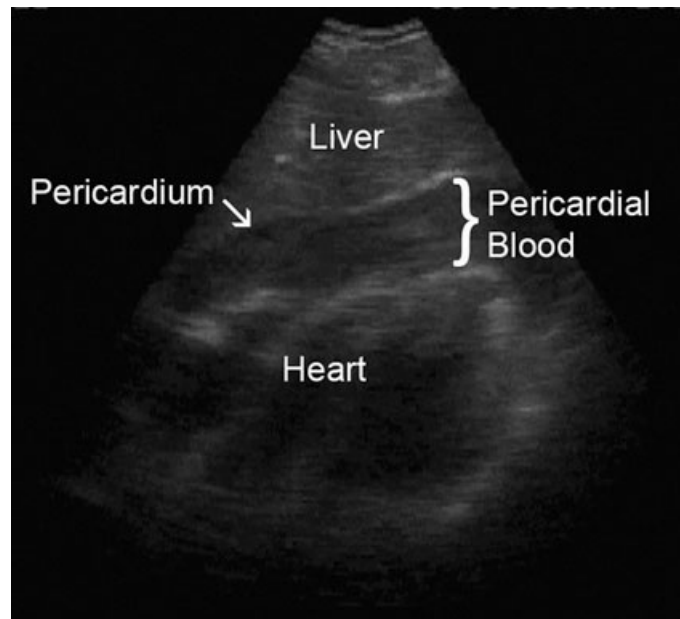

Figure 9-5 Penetrating cardiac injury with hemopericardium visualized on bedside ultrasound. Note the large amount of blood outside the heart within the pericardial sac.

Massive hemothorax is defined as the loss of 1,500 mL or more of blood into a pleural space during the first hour after injury, or ongoing thoracic blood loss at least 200 mL/hour of blood over 4 hours. Clinical diagnosis may be made by the presence of diminished breath sounds and dullness to percussion. These physical findings may be difficult to determine in a loud emergency room. Chest x-ray may confirm the presence of hemothorax. Treatment involves tube thoracostomy and volume resuscitation to restore euvolemia. Thoracotomy for control of hemorrhage is indicated for either of the above criteria. Autotransfusion of shed blood may be a useful adjunct to decrease utilization of banked blood products. The source of bleeding is most frequently intercostal vessels but lacerated lung parenchyma, lacerated intercostal muscles, great vessels, or the atrial injuries have also been reported as causes.

Flail chest occurs when two or more adjacent ribs are fractured in two or more places. This creates an unstable segment of the chest wall that moves paradoxically out of phase with the respiratory cycle during spontaneous ventilation. It can be recognized on inspection by the paradoxical movement of the flail segment. Intubation with positive pressure ventilation using ambu bag or ventilator takes away this finding. A commonly associated injury that results from the flail segment is contusion to the underlying lung. The contusion results in a ventilation–perfusion mismatch and is the primary cause of the hypoxia and hypercarbia seen with flail chest. Pulmonary contusion, coupled with pain from the fractured ribs, impairs respiratory function. Treatment involves aggressive pain control measures, as well as tube thoracostomy for an associated pneumothorax or hemothorax. Intubation with mechanical ventilation is used in patients who develop respiratory failure. Intravenous fluids should be administered judiciously because aggressive hydration is associated with sequestering of fluid in the contused lung, which will increase the ventilation–perfusion mismatch and exacerbation of hypoxia and hypercarbia. Operative stabilization of the flail segment in select patients reduces morbidity.

Potentially Severe Injuries Detected during Secondary Survey

Simple pneumothorax occurs when gas enters the pleural space, causing collapse of the ipsilateral lung. Gas may be introduced from the atmosphere in a penetrating injury, or it may emanate from an injury to the lung parenchyma or tracheobronchial tree. Physical examination typically reveals diminished breath sounds on the affected side, though this finding is variable in the noisy environment of the trauma resuscitation area. Hyperresonance to percussion may be present. Diagnosis is made by plain radiography of the chest or bedside ultrasound. Posttraumatic pneumothorax visible on plain radiography of the chest should be treated by tube thoracostomy for reexpansion of the lung. Pneumothorax not seen on plain film but noted on CT of the chest requires observation but may not need a chest tube. Positive pressure ventilation results in tension pneumothorax more frequently with small CT-diagnosed pneumothoraces than spontaneous respiration, so a chest tube should be considered early in the treatment phase to minimize this risk.

Hemothorax results when blood or clot accumulates within the pleural space. The source of hemorrhage is most commonly from the chest wall or pulmonary parenchyma. Lacerated intercostal vessels, both venous and arterial, may bleed significantly. On physical examination, decreased breath sounds and dullness to percussion are typical findings. Chest x-ray will confirm the diagnosis in a stable patient. Treatment involves placement of a large-bore (36-French) chest tube (Figure 9-6). Postprocedure x-rays should be obtained to confirm satisfactory evacuation of the hemothorax and tube location. Retained hemothorax should be treated by early thorascopic evacuation, usually within 5 days, as the risk of infection (empyema) or entrapped lung increases significantly after this time frame.



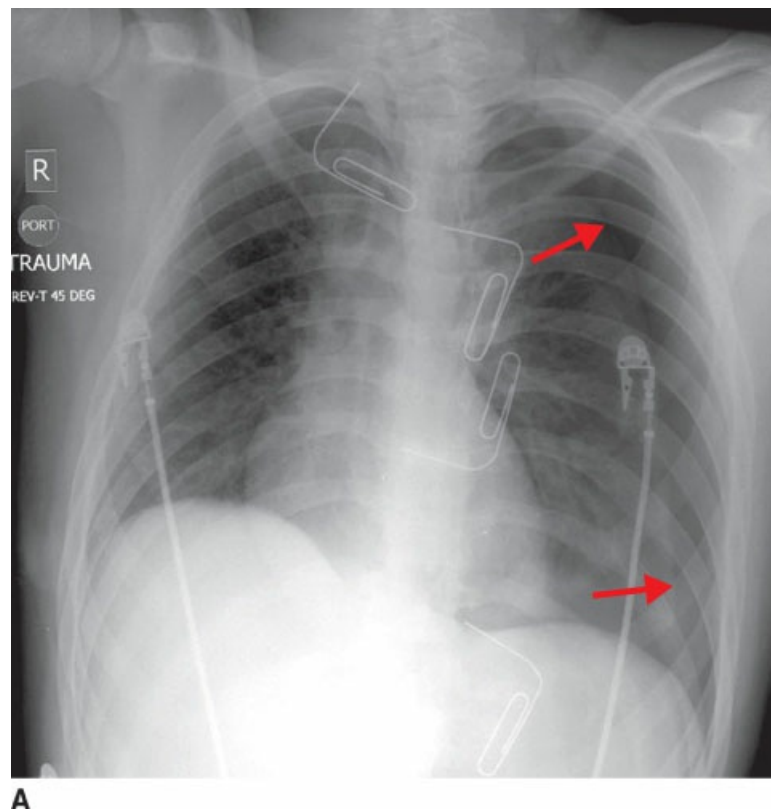

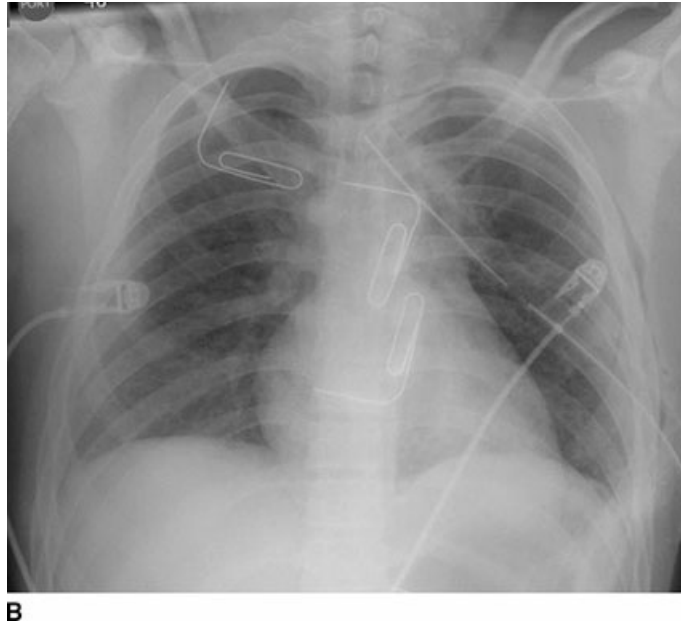

Figure 9-6 Left pneumothorax after penetrating chest injury. **A**, Lung markings are absent along the periphery of the left hemithorax. **B**, After insertion of a left chest tube, the lung has reexpanded.

Blunt aortic injury (BAI) is a relatively uncommon but potentially lethal injury that is associated with rapid deceleration such as seen with a motor vehicle collision and falling from heights. The mechanism is the result of a shearing force that occurs at the junction of the mobile aortic arch with the immobile descending aorta in the posterior mediastinum. Direct compression of the aorta may play a role as well. Full-thickness aortic rupture results in rapid exsanguination and death within minutes after the injury. In survivors, the rupture is typically contained by the adventitial layers of the aorta. Intimal flaps or pseudoaneurysms may develop as well. BAI is suggested by mediastinal widening (>8 cm) seen on a portable chest x-ray. Additional radiographic signs associated with BAI include mediastinal widening, apical capping, loss of normal aortic contour, depression of the left mainstem bronchus, loss of the paratracheal stripe, obliteration of the aortopulmonary window, nasogastric tube deviation, left hemothorax, and fractures of the first or second ribs (Figure 9-7). However, absence of these findings does not eliminate an aortic injury, and patients with concerning mechanism of injury should undergo contrast-enhanced chest CT to assess the aorta (Figure 9-8). Left untreated, a significant number of aortic injuries will go on to free rupture and death. Endovascular techniques (TVAR) have replaced the open repair via a left posterolateral thoracotomy. Paraplegia may result when the stent graft occludes the intercostal vessels, resulting in ischemia to the spinal cord. Occasionally, aortic repair must be delayed because of severity of other injuries or comorbidities. In such cases, aggressive blood pressure (BP) control is necessary to decrease the risk of free aortic rupture.

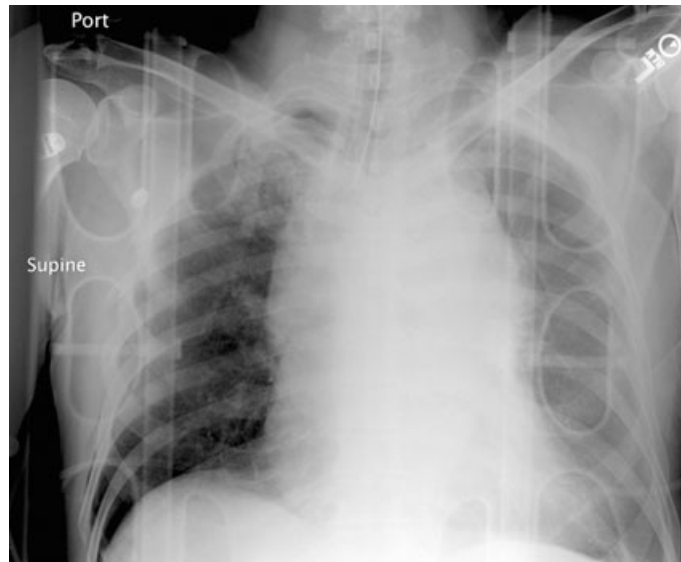

Figure 9-7 Chest x-ray in a patient with blunt aortic injury. The mediastinum is markedly widened, the aortic contour is abnormal, a left apical cap is present, the trachea is deviated toward the right, upper rib fractures are present, and a left hemothorax is noted.

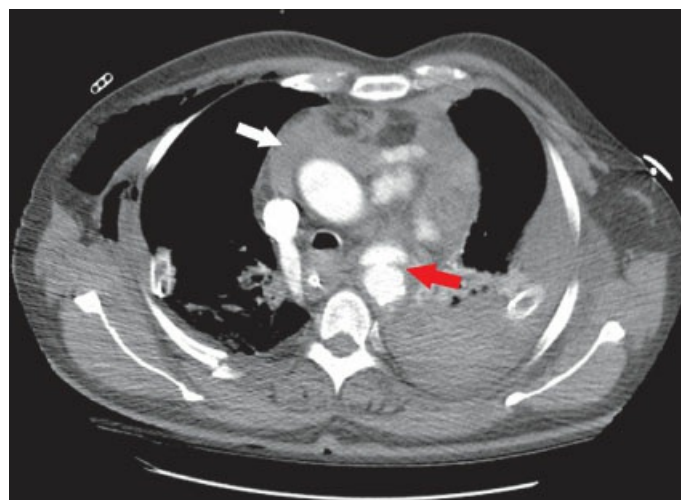

Figure 9-8 Chest CT in a patient with blunt aortic injury. Blood is present within the mediastinum (*white arrow*), and a pseudoaneurysm of the descending aorta is depicted by the *red arrow*.

Rib fractures are the most common injury of the chest after blunt trauma. Fractured ribs are diagnosed on physical examination by noting point tenderness along a rib. They may or may not be seen on plain radiographs of the chest. CT of the thorax is quite sensitive for diagnosing rib fractures but is seldom indicated to make the diagnosis of a fracture. The location of fractured ribs helps associated injuries. As mentioned previously, fracture of the first three ribs is associated with aortic or great vessel injury. Fractures of the midthoracic ribs are frequently associated with pulmonary contusion and/or hemopneumothorax. Lower rib fractures have an association with diaphragmatic, liver, and spleen injuries. The management of fractured ribs is directed at the provision of adequate analgesia to allow for oxygenation, ventilation, and clearance of secretions. Otherwise, healthy young patients with one or two rib fractures may be safely managed with oral narcotic analgesics and discharged from the ED. Older patients, or those with multiple rib fractures, generally

require inpatient admission. Intravenous patient-controlled analgesia and thoracic epidural catheterization are options that provide effective analgesia and avoid intubation. The goal of treatment is to avoid splinting from pain, which impairs secretion clearance and which may result in atelectasis and subsequent pneumonia. Elderly patients with multiple rib fractures fare worse than their younger counterparts.

ED Thoracotomy

Patients presenting to the ED in profound shock or in pulseless electrical activity may not respond to cardiopulmonary resuscitation (CPR) and volume resuscitation. In selected cases, resuscitative left thoracotomy may be beneficial and should be considered as a life-saving maneuver. Resuscitative thoracotomy allows several goals to be accomplished quickly. These include pericardiotomy for release of cardiac tamponade, open cardiac massage (which is superior to closed chest compression to restore perfusion, particularly in hypovolemia), cross-clamping of the descending aorta at the diaphragm, increasing BP, intracardiac administration of resuscitative drugs, direct control of intrathoracic hemorrhage, and potential relief of air embolism. This procedure should be considered in penetrating trauma victims who lose vital signs <15 minutes before arrival or in the ED. Patients with pericardial tamponade who are too unstable for transport to the operating room are candidates for ED thoracotomy as well. In contrast, prolonged cardiac arrest after penetrating injury, massive blunt trauma with prehospital cardiac arrest or pulseless electrical activity do not benefit from ED thoracotomy. Resuscitative thoracotomy should not be performed unless a surgeon capable of managing complex truncal injuries is immediately available. The survival rate for ED thoracotomy is highest with knife injuries to the right heart or atrium but still only range from 1% to 10% in most studies.

ABDOMINAL INJURY

Background

Abdominal trauma results from either penetrating wounds or blunt force. Penetrating injuries occur with low-energy stab wounds and high-energy gunshot wounds. Blunt traumatic injury occurs after falls, assaults, crush injuries, and motor vehicle crashes.

Unexplained hypotension in an injured patient requires immediate consideration of intra-abdominal injury. Life-threatening intra-abdominal hemorrhage is a common source of shock that must be considered during the primary survey. Rapid diagnosis and treatment of intra-abdominal hemorrhage is critical.

Anatomic Considerations

The torso is divided into several regions (Figure 9-9). The flank is defined as the region between the anterior and posterior axillary lines, the lower ribs, and the iliac crest. The back is bounded by the spinous processes, the posterior axillary line, the lower ribs, and the iliac bone. Injuries to any of these areas can involve the peritoneal cavity and/or retroperitoneum. The abdominal contents are partially protected by the rib cage, the pelvis, and the lumbar spine as well as the abdominal wall musculature. The pancreas, kidneys, bladder, aorta, inferior vena cava, duodenum, ascending and descending colons, and rectum reside in the retroperitoneum.

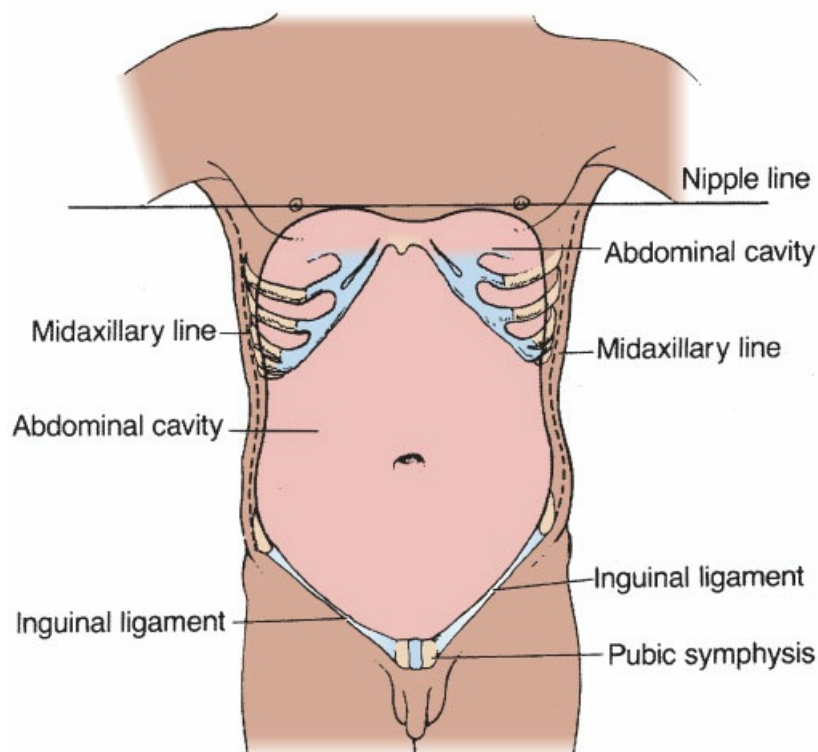

Figure 9-9 Surface landmarks of the abdominal cavity.

The location, volume, and size of these organs affects injury patterns observed with both blunt and penetrating trauma. For example, penetrating wounds in the third trimester of pregnancy can involve the uterus and/or fetus. The small bowel and mesentery are the most frequently injured organs with penetrating wounds. During rapid deceleration that occurs during a motor vehicle crash, the spleen and liver are more mobile relative to hollow viscus organs resulting in a higher frequency of injury.

Initial Evaluation

The history and mechanism of a traumatic injury are important in determining the relative risk and location of injuries. This is frequently provided by prehospital personnel and can be quickly obtained while the patient is being transferred to the gurney. The exam starts with complete exposure and thorough examination of the abdomen, flanks, and back. Identification of old scars, bruising, puncture wounds, lacerations, asymmetry, and distension all provide insights into what may be injured.

Palpation of the abdomen in trauma patients is essential but may be unreliable due to altered mental status from alcohol, drug use, head injury, or shock. Palpation may reveal focal or diffuse tenderness, signs of peritoneal irritation, distension due to intra-abdominal hemorrhage, and fascial and muscular defects in the abdominal wall. Examination of the pelvis should be performed, looking for pelvic bony instability or pain. Serial abdominal exams should be performed to minimize the risk of missed injury. Digital rectal examination should be performed in cases of suspected intra-abdominal trauma and when pelvic fracture is suspected.

Adjunctive Diagnostic Tools

If there is no evidence of urethral injury or a high-riding prostate on rectal examination, insertion of a urinary

catheter can help guide fluid resuscitation and reveal hematuria from renal or bladder injuries. A supine abdominal x-ray of the abdomen and pelvis may be useful to determine the presence and location of bullets or other foreign bodies (Figure 9-10). The FAST abdominal ultrasound exam is quick and easy to perform and has supplanted diagnostic peritoneal lavage to assess for intraperitoneal bleeding. FAST evaluates for free fluid in the abdomen or pericardium using ultrasonographic views of the right and left upper quadrants, pericardium, and pelvis (Figure 9-11). It is accurate under many conditions and may be reliably performed by surgeons and emergency physicians, as well as radiologists.



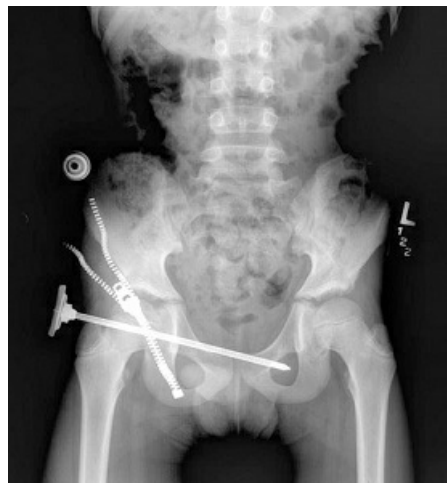

Figure 9-10 Penetrating trauma with impaled foreign body. Plain x-ray revealed trajectory concerning for peritoneal penetration and pelvic organ injury.

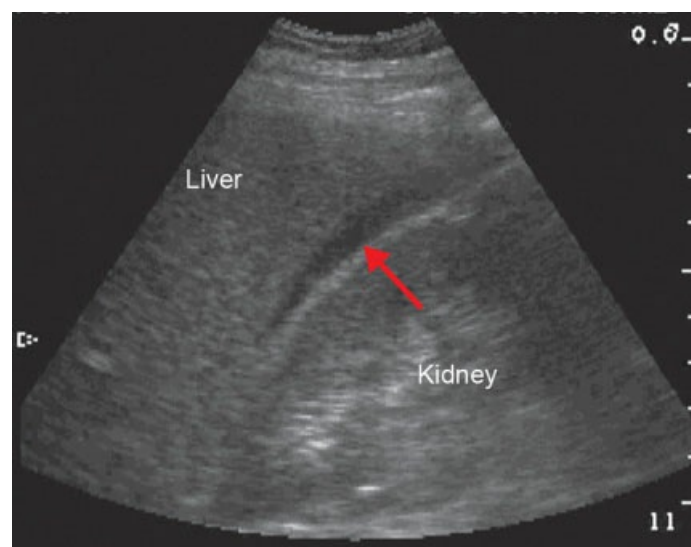

Figure 9-11 Positive FAST examination. Hypoechoic (*dark* [arrow]) blood is noted in Morison's pouch between the liver and right kidney.

CT scanning has dramatically changed the evaluation of the abdomen for injury and is the gold standard for diagnosing injury to any of the intraperitoneal or retroperitoneal organs in the hemodynamically stable patient.

Operative Care

A hypotensive victim of blunt abdominal trauma who does not respond to volume resuscitation is considered to have an intra-abdominal source of bleeding until proven otherwise. Spinal cord or neurologic injury can cause hypotension, but uncontrolled intra-abdominal hemorrhage occurs far more frequently. The most common source of hemorrhage is the spleen and/or liver. Rapid surgical management to secure hemostasis is required in this situation.

Penetrating wounds with peritonitis require prompt laparotomy, as the incidence of visceral injury is extremely high. Bullets may ricochet and fragment, and one should never assume that skin wounds from penetrating injury connect in a straight line. Hemodynamically stable patients with a penetrating wound in the right upper quadrant or right thoracoabdominal region should be managed nonoperatively when the only organ injured is the liver. In addition, stable patients without peritonitis may have wounds that are limited to the abdominal wall. CT scans can help avoid a nontherapeutic laparotomy. Low-velocity injury to the abdomen from sharp objects should also undergo local wound exploration to determine if the fascia and/or peritoneum has been violated. When there is violation, laparotomy is indicated to manage injuries.

Penetrating flank wounds and back wounds from firearms are managed like abdominal wounds, but contrast-enhanced CT scan with both oral and rectal contrast allows for accurate identification of injuries in stable patients. Penetrating trauma to these regions causes retroperitoneal organ injury more frequently. Any hypotensive patient with a penetrating wound in the abdomen, flank, or back should undergo emergent exploratory laparotomy to control the bleeding.

INJURY TO SPECIFIC ORGANS

Liver

Blunt liver injuries are graded from I to VI in severity, with grade I injuries represented by small capsular hematomas or parenchymal lacerations less than 1 cm in depth, and grade VI injuries resulting from avulsion of the liver from its vascular pedicles (Table 9-4). Most liver injuries are self-limiting in nature. CT scan is the diagnostic modality of choice, providing anatomic detail and accurate grading of the injury (Figure 9-12) in the hemodynamically normal patient. Ongoing bleeding such as contrast extravasation may require embolization to control the hemorrhage. Higher-grade liver injuries, including those involving the hepatic veins or retrohepatic vena cava, may result in massive hemorrhage, requiring urgent operative intervention and damage control surgical techniques, as outlined in a subsequent section.

TABLE 9-4 Liver Injury Scale

Grade ^a	Injury Description
I	Hematoma Subcapsular, nonexpanding, <10% surface area
	Laceration Capsular tear, nonbleeding, <1 cm in depth
II	Hematoma Subcapsular, nonexpanding, 10%–50% surface area
	Intraparenchymal, nonexpanding, <10 cm in diameter

	Laceration	Capsular tear, active bleeding; 1–3 cm parenchymal depth, <10 cm in length
III	Hematoma	Subcapsular, >50% surface area or expanding; ruptured subcapsular hematoma with active bleeding; intraparenchymal hematoma >10 cm or expanding
	Laceration	>3 cm parenchymal depth
IV	Hematoma	Ruptured intraparenchymal hematoma with active bleeding
	Laceration	Parenchymal disruption involving 25%–75% of hepatic lobe or 1–3 segments within a single lobe
V	Laceration	Parenchymal disruption involving >75% of hepatic lobe or >3 segments within a single lobe.
	Vascular	Juxtahepatic venous injuries (i.e., retrohepatic vena cava/central major hepatic veins)
VI	Vascular	Hepatic avulsion

^aAdvance one grade for multiple injuries up to grade III.



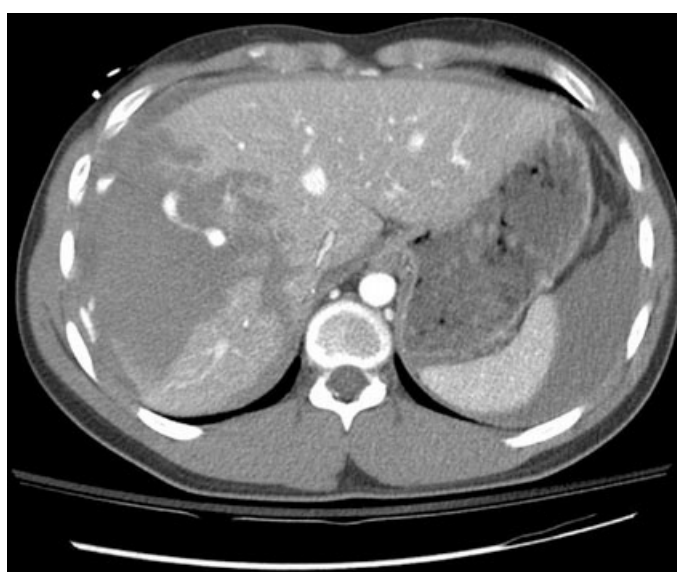

Figure 9-12 CT scan of the abdomen in a patient with blunt abdominal trauma and extensive hepatic injury.

Spleen

The spleen is frequently injured in blunt abdominal trauma. As with the liver, injuries are graded I to VI, with higher-grade injuries more likely to require intervention (Table 9-5). Splenic salvage is preferred but must be balanced with the risk of bleeding and death. CT scan allows for accurate assessment of the degree of splenic injury and also assesses for concomitant injuries. Nonoperative management is used for hemodynamically stable patients, particularly with low-grade splenic injuries (Figure 9-13). Recurrent hemorrhage or development of peritonitis signals failure of nonoperative management and should be followed by expeditious laparotomy or embolization. Splenic injury with active bleeding and hypotension requires either total splenectomy or splenorrhaphy. Hemodynamically stable patients with IV contrast extravasation on dynamic CT scan can be managed by angioembolization for splenic salvage (Figure 9-14). Splenectomized patients should undergo postoperative vaccination for encapsulated organisms such as pneumococcus and meningococcus to reduce the risk for the rare but potentially fatal complication of overwhelming postsplenectomy infection.

TABLE 9-5 Splenic Injury Scale

Grade ^a		Injury Description
I	Hematoma	Subcapsular, nonexpanding, <10% surface area
	Laceration	Capsular tear, nonbleeding, <1 cm in depth
II	Hematoma	Subcapsular, nonexpanding, 10%–50% surface area Intraparenchymal, nonexpanding, <5 cm in diameter
	Laceration	Capsular tear, active bleeding; 1–3 cm parenchymal depth that does not involve a trabecular vessel
III	Hematoma	Subcapsular, >50% surface area or expanding; ruptured subcapsular hematoma with active bleeding; intraparenchymal hematoma >5 cm or expanding
	Laceration	>3 cm parenchymal depth or involving trabecular vessels
IV	Hematoma	Ruptured intraparenchymal hematoma with active bleeding
	Laceration	Laceration involving segmental or hilar vessels producing major devascularization (>25% of spleen)
V	Laceration	Completely shattered spleen
	Vascular	Hilar vascular injury, which devascularizes spleen

^aAdvance one grade for multiple injuries up to grade III.

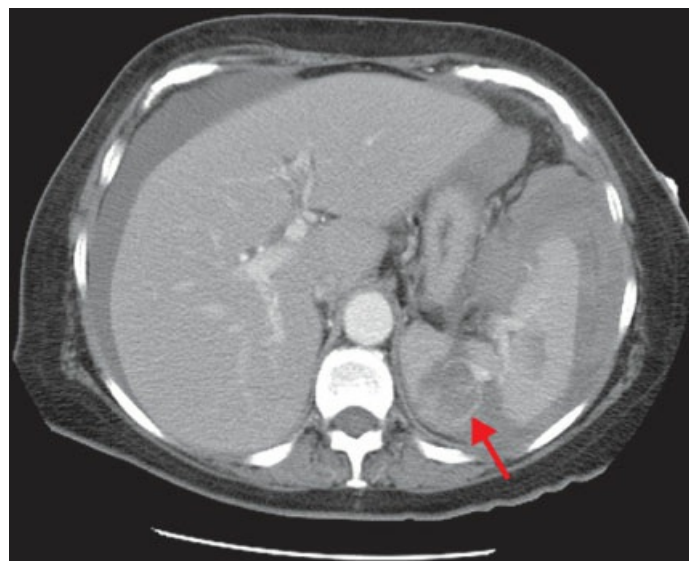

Figure 9-13 Splenic injury, as demonstrated by CT of the abdomen. Diffuse hemoperitoneum is present.



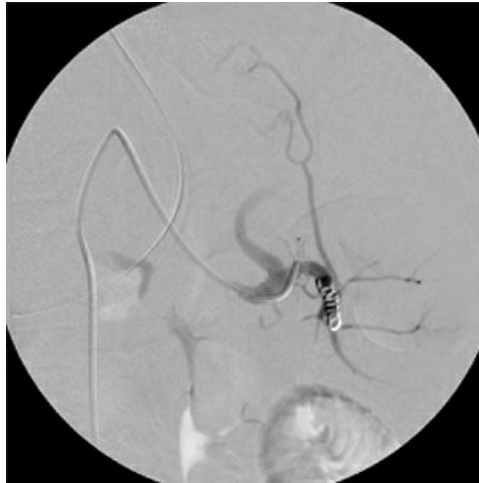

Figure 9-14 Angiographic embolization of splenic hemorrhage after blunt abdominal trauma. Metallic coils have been placed within the splenic artery.

Pancreas

Injury to the pancreas is uncommon due to its protected retroperitoneal location. This location makes diagnosis by physical examination difficult. Any patient presenting with significant blunt force to the lower chest and upper abdomen should undergo CT scan for early diagnosis of any injury, particularly to the pancreas. Transection of the body of the pancreas may occur by compression against the vertebral column. When the fracture in the parenchyma is to the left of the superior mesenteric artery, distal pancreatectomy with or without splenic salvage is the optimal management. Injuries of the pancreatic head can be challenging. Initial management is usually at controlling hemorrhage and drainage of the disrupted pancreatic tissue. Small injuries of the pancreas not involving the main pancreatic duct may be managed with drainage. Stab wounds to the back can injure pancreatic parenchyma and ducts. Evaluation may include CT scanning, magnetic resonance cholangiopancreatography (MRCP), and endoscopic retrograde cholangiopancreatography (ERCP).

Diaphragm

Blunt rupture of the diaphragm usually extends from the gastroesophageal (GE) junction into the tendinous portion of the central diaphragm. Rarely, blunt injury may result in complete avulsion of the posterior muscular insertion from the ribs (Figure 9-15). Repair is done with interrupted or running permanent suture to minimize the risk of recurrence. Care should be taken to avoid injury to the branches of the phrenic nerve when possible.

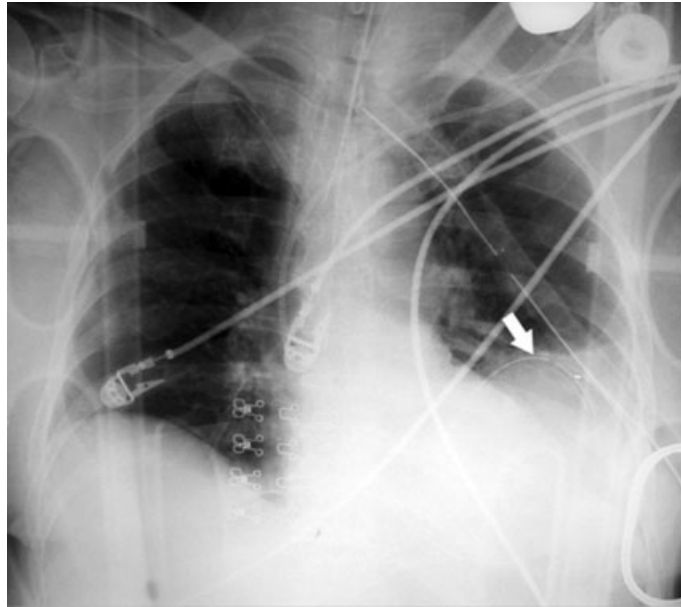

Figure 9-15 Blunt rupture of the left diaphragm. The nasogastric tube is visualized in the left hemithorax (arrow).

Low-velocity penetrating injury to the diaphragm can occur without pneumothorax or evidence of peritoneal injury. Left-sided diaphragmatic injuries are particularly concerning because of the risk of development of diaphragmatic hernia and visceral incarceration if not repaired. In addition, left-sided diaphragmatic wounds are commonly associated with injuries of the stomach, colon, spleen, and small intestine. Unfortunately, small penetrating injuries of the diaphragm are not readily diagnosed by CT. For these reasons, there should be a low threshold for diagnostic laparoscopy or thoracoscopic evaluation of the left diaphragm for penetrating injury to the left thoracoabdominal region. Small injuries of the right diaphragm may be managed without surgical repair because the liver is protective against herniation.

Kidneys

The kidneys, like the pancreas, are relatively protected from injury because of their retroperitoneal location, as well as encasement within Gerota's fascia. Blunt renal trauma rarely requires operative intervention unless there is a ureteral injury or disruption of the renal pelvis. Nephrectomy may be necessary for massive destruction of the parenchyma (grade IV or higher) or injury involving the hilum. Penetrating injuries are self-limiting under most circumstances unless the vessels are involved. Foley catheter drainage should be maintained for 7 to 10 days, or until hematuria resolves.

Small Intestine and Mesentery

Blunt perforation of the small intestine may occur as the result of compression and resultant blowout, or by avulsion of the mesenteric blood supply. Contusion to bowel wall may result in a delayed perforate. An abdominal "seatbelt sign" increases the risk for bowel injury. Mesenteric tears with hemorrhage from the arcade vessels can occur in deceleration injury and should be suspected when CT scan shows fluid without a solid organ injury. The small bowel and mesentery are frequently injured by knife and gunshot wounds.

Repair is generally straightforward and involves closure with absorbable or nonabsorbable suture. Stapled repair or resection with anastomosis is appropriate for injuries involving the mesentery.

Colon

Injury to the large intestine from low- and high-velocity projectiles can often be repaired primarily. More extensive wounds that involve the mesentery may be managed by resection with primary reanastomosis. Colostomy is seldom required in colonic trauma. Injuries to the extraperitoneal rectum should be considered for fecal diversion to avoid perineal sepsis while the wound heals. Patients with colonic trauma and multiple other injuries or profound shock may also be considered candidates for temporary diverting colostomy because of their increased risk for anastomotic breakdown.

Damage Control

Patients presenting with shock and ongoing hypotension benefit from an abbreviated laparotomy that controls hemorrhage and/or contamination. This is commonly referred to as a damage control laparotomy. The “lethal triad” of hypothermia, acidosis, and coagulopathy can be worsened by prolonged operation and is almost universally fatal if not halted. Control of immediate life-threatening hemorrhage is achieved by suturing of bleeding vessels and packing solid organ injuries with laparotomy pads. Injured segments of the intestine may be resected and left in discontinuity to minimize operative time. Damage control surgery usually takes 60 to 90 minutes, with expedient transfer of the patient to the intensive care unit for ongoing resuscitation, rewarming, and correction of coagulopathy. Once stabilized, usually 12 to 48 hours after initial presentation, the patient is returned to the operating room for staged removal of hemostatic packing, reconstruction of the gastrointestinal tract, and definitive repair of other injuries.

Abdominal Compartment Syndrome

Aggressive crystalloid volume resuscitation can result in sequestering of fluids in the retroperitoneum and peritoneal cavity (third spacing). When the intraperitoneal pressure is greater than 25 mm Hg and there is organ dysfunction, there should be concern for the development of abdominal compartment syndrome (ACS). ACS compromises blood flow to the abdominal and retroperitoneal viscera. Diaphragmatic excursion is reduced and evident by increased airway pressure, reduced tidal volumes, hypoxia, and eventually hypercapnia. When left untreated or when there is a delay in diagnosis, ACS results in multiple organ dysfunction syndrome (MODS) and is commonly fatal. The clinical triad of decreased urine output, increased airway pressures, and elevated abdominal pressure constitutes ACS. Diagnosis is facilitated by measuring the bladder pressure, which indirectly represents the intraperitoneal pressure. Treatment is prompt decompression by making a midline laparotomy incision. This allows prompt decompression and restoration of pulmonary function. Renal perfusion is restored, and urinary output increases. The abdominal cavity and fascia can often be closed after swelling of the viscera has subsided, but occasionally prolonged wound care, skin grafting, or complex closure techniques are required.

PELVIC FRACTURES

Significant force is typically required to fracture the large bones of the pelvis, such as seen with motor vehicle collisions, pedestrian–vehicle collisions, and falls from great heights. The fracture patterns are typically classified by the mechanism of injury: anterior–posterior (AP) compression, lateral compression (LC), or vertical shear. Of the three forces of transmitted energy, the LC mechanism is the most common and the most stable because it is less likely to lead to ligamentous disruption of the sacroiliac joint. The AP compression fracture pattern (Figure 9-16) is also known as the open book pelvic fracture. The symphysis pubis is disrupted and the iliac wings open, leading to variable amounts of sacroiliac ligamentous disruption. The appearance of the pelvis on radiologic imaging does not necessarily indicate the full extent of the distraction of the pelvic bones that occurred on initial impact. The least common pelvic ring disruption but most unstable is the vertical shear injury pattern, which is caused by a severe vertical force that may disrupt the hemipelvis from the spine, or create a fracture through the iliac wing. This fracture pattern is often associated with other abdominal, pelvic, or vascular injuries.



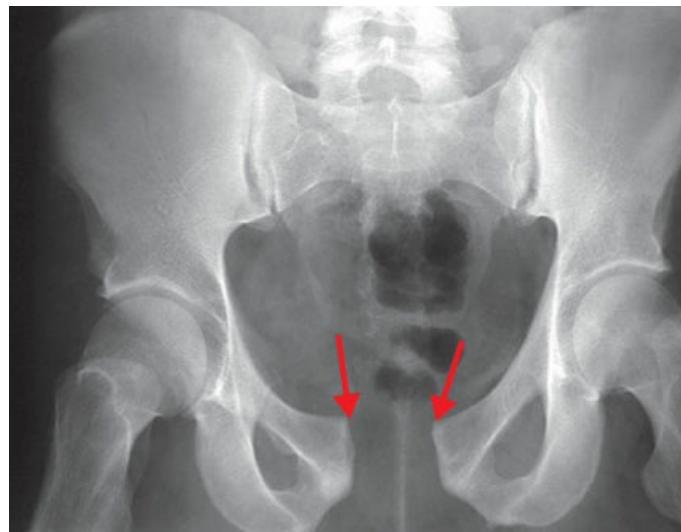

Figure 9-16 Open book pelvic fracture from anteroposterior compression injury.

Pelvic fractures may be suspected on the basis of history and physical findings. If the patient is conscious, pain is usually present, particularly with palpation. There may be bruising to the lower abdomen, hips, buttocks, or lower back. The bony pelvis should be manually palpated gently to illicit tenderness, deformity (such as a widened symphysis pubis), or movement with gentle compression. Examination should also include inspection of the perineum for open wounds, which would signify an open pelvic fracture. The lower extremities should be examined for alignment, length discrepancy, and pelvic pain with movement. In symptomatic patients, a plain x-ray of the pelvis is indicated to evaluate for a pelvic fracture. Dynamic helical CT scan of the pelvis offers a means of evaluating the integrity of the bony pelvis, as well as the internal pelvic structures. Extravasation of intravenous contrast is a sign of ongoing hemorrhage and should prompt consideration for early angioembolization. CT scan also allows for evaluation of the lower genitourinary tract. Hemorrhage associated with a pelvic fracture is related to the fracture edges, presacral venous plexus, or, in approximately 10% of patients, an arterial source.

Because of the high kinetic energy necessary to disrupt the pelvic ring, rapid assessment for other sources of blood loss should be performed. Bleeding from the fracture edges or small veins can be minimized by

stabilizing the pelvis. There are several simple methods to achieve this, ranging from wrapping a sheet tightly around the pelvis to applying a pelvic binder or external fixator. These methods work best for AP compression injuries to restore the alignment of the pelvic bones. Ongoing bleeding from an arterial source requires intervention. As a general rule, surgical exploration is not the best option to control pelvic hemorrhage. Surgical exploration by opening the peritoneum releases the tamponading of the retroperitoneal venous bleeding. If the patient is taken to surgery for other injuries, such as a ruptured spleen, the pelvic hematoma can be packed with laparotomy pads. The preferred method to control arterial hemorrhage is catheter-directed embolization.

Lower genitourinary injuries can occur with pelvic fractures because of the close proximity of the bladder and prostate to the pubic bones; they are usually suspected because of hematuria. Blunt mechanisms produce two types of bladder injury, namely, intraperitoneal and extraperitoneal lacerations. Extraperitoneal injury results from the ligamentous attachments, which secure the bladder to the pelvic bones, tearing the bladder wall. The diagnosis is made by a cystogram demonstrating extravasation into the retroperitoneum. Treatment is decompression of the bladder with a Foley catheter until the laceration heals, typically 7 to 10 days. Blunt force to the lower abdominal wall when the bladder is distended results in a disruption of the dome of the bladder, which is intraperitoneal. This injury may or may not be associated with pelvic fractures. The diagnosis is made by CT cystogram revealing contrast extravasation into the peritoneal cavity. Intraperitoneal bladder injury requires surgical exploration and repair. Typical signs associated with urethral injury are scrotal hematoma, blood at the urethral meatus, and a high-riding or nonpalpable prostate gland on rectal exam. A retrograde urethrogram should be done to evaluate for injury before passage of a Foley catheter in these cases. Blind passage of a catheter in a patient with a partial urethral tear can lead to worsening of the injury or complete transection. Inability to pass a catheter or identification of a urethral injury will require urologic consultation for definitive management. The urethra can also be injured directly with penetrating trauma or blunt force mechanisms such as straddle injuries.

PENETRATING NECK TRAUMA

The neck is a highly complex anatomic region with critical vascular, neurologic, and aerodigestive structures concentrated within a very small area. Any wound that violates the platysma muscle carries a risk of injury to the great vessels, trachea, esophagus, and spinal cord, and therefore requires further assessment. For purposes of clinical evaluation and management of penetrating wounds, the anterior neck (from the midline to the anterior border of the sternocleidomastoid muscle) is divided into three zones as illustrated in Figure 9-17.

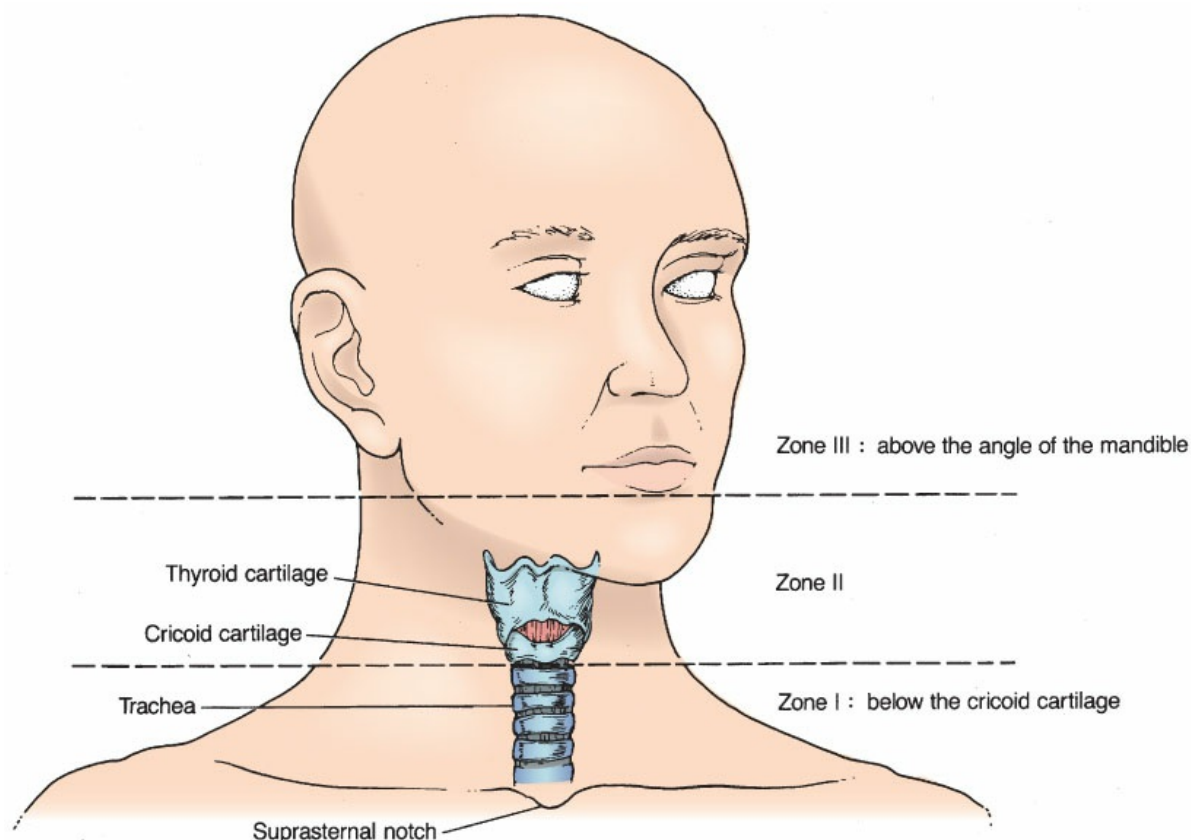

Figure 9-17 Zones of the neck.

Initial evaluation of patients with penetrating neck wounds is determined by the physical examination and physiologic status. Shock or hard signs of injury to any of the vital structures in zones I and II mandate immediate operative exploration to control hemorrhage. In the hemodynamically stable patient, a more selective approach is taken for injuries to both zone I and zone III because of the difficulty in examining and operatively exposing structures in these areas. Controversy continues to center around hemodynamically stable patients with an injury located in zone II and no signs or symptoms suggestive of a major injury. Traditional evaluation includes angiography, bronchoscopy, and esophagoscopy in conjunction with esophagography.

There is a growing body of literature to support the use of contrast-enhanced CT for evaluation of penetrating neck injury. Several prospective studies evaluating the use of CT angiography in penetrating neck trauma have demonstrated a sensitivity approaching 100% and a negative predictive value over 90%. One of the recognized limitations of the use of CT in the evaluation of penetrating neck trauma is the difficulty in detecting the trajectory of knife wounds. Specifically, small pharyngoesophageal wounds are difficult to detect with CT scan. Despite these limitations, the literature supports an increasing role for the use of CT in evaluating stable patients with a penetrating wound to any zone of the anterior neck.

Aerodigestive Tract Injury

Aerodigestive tract injuries are seen in 10% of penetrating trauma to the neck. Airway management is paramount. The need for a surgical airway (cricothyroidotomy) should always be considered in any patient who might have a tenuous or compromised airway.

The preferred method of evaluating for an injury to the larynx and trachea involves a combination of direct laryngoscopy and bronchoscopy. Laryngeal injuries are classified as supraglottic, glottic, and subglottic. Supraglottic injuries typically result in a depression of the superior notch of the thyroid cartilage and are associated with a vertical fracture of the thyroid cartilage. Disruption of the thyroid cartilage results in a glottic injury. An injury to the subglottic region usually involves the lower thyroid and cricoid cartilage. Early definitive repair for any laryngeal injury should be the goal because of the higher incidence of stricture formation with delayed repair. Subglottic injury to the trachea should be repaired in one layer with absorbable suture. When there is an associated esophageal or arterial injury, the risk of fistulization between the two repairs is reduced by interposing a vascularized pedicle of omohyoid or sternocleidomastoid muscle. Operative management of cervical esophageal injuries requires meticulous debridement, a two-layer closure of the wound, and closed suction drainage. Injuries limited to the hypopharyngeal region can be safely managed conservatively including a nasogastric tube for feeding and an empiric course of parenteral antibiotics.

Vascular Injury

The approach to evaluation of a vascular injury in the neck is dictated by the patient's hemodynamic status and neurologic assessment. Observation or expectant management is advocated for patients who are comatose. Simple ligation of an artery is an option for those patients presenting with exsanguination or when a temporary shunt cannot be placed. The carotid artery should be repaired when the patient has an intact or alternating neurologic examination. Repair may be performed by a direct operative approach or using endovascular techniques in the stable patient. Angiographic intervention is particularly applicable in zone III injuries to the internal carotid artery located at the base of the skull because of the difficulty in accessing this area.

The most common vascular injury with penetrating wounds is the internal jugular vein. In the hemodynamically unstable patient, any venous injury should be managed by simple ligation. Otherwise, an injury to the internal jugular vein should be repaired by lateral venorrhaphy or patch venoplasty. Despite the method of repair, subsequent thrombosis is common.

Spinal Cord Injury

Approximately 10% of penetrating neck wounds are associated with a spinal cord or brachial plexus injury. Injuries to the spinal cord above the fourth cervical vertebrae are associated with a high mortality. Steroids are contraindicated in the management of any spinal cord injury.

EXTREMITY TRAUMA

Extremity injuries are common in both blunt and penetrating trauma and may range in severity from trivial to limb and even life threatening. During the primary survey, potentially lethal injuries such as major vascular injuries, open fractures, crush injuries, and near amputations should be stabilized by application of a splint. The history obtained from prehospital personnel may imply significant blood loss at the scene or during transport. Exsanguinating hemorrhage from a major vascular injury should be treated initially with direct pressure or by application of a tourniquet proximal to the wound. During the secondary survey, a detailed

neurovascular examination of each extremity should be performed and include evaluation of peripheral pulses, sensation, motor function, and range of motion. Palpation may elicit tenderness suggestive of fracture or soft tissue injury. Deformity of the extremity is typically associated with fractures and/or dislocations.

Vascular injuries can be obvious or occult. The “hard signs” of acute injury include pulsatile bleeding, expanding hematoma, bruit, and a pale, cool, pulseless extremity with or without paresthesia or paralysis. Hard signs of a vascular injury are an indication for immediate operative exploration. Physical findings that may be suggestive, but not diagnostic for vascular injury, are termed “soft signs.” These are nonexpanding hematoma or diminished pulses. Doppler ultrasound provides a useful adjunct to examination of the vascular system and allows calculation of the ankle–brachial index (ABI). The ABI is calculated by measuring the systolic BP (by Doppler probe) divided by the systolic pressure in the brachial artery. Normally, this ratio is ≥ 1 ; values < 0.9 are suggestive of arterial injury or occlusion. In this setting, further diagnostic evaluation with CT angiography is indicated.

Radiographic imaging is indicated for any extremity deformity, bony tenderness, or joint swelling as part of the secondary survey. If a fracture is identified, imaging should also include the bones above and below the fracture. Fractures are characterized by bony location, comminution, angulation, and whether they are closed or open with communication to the skin. Open fractures lead to bacterial contamination and risk of complications such as wound infection, osteomyelitis, poor bone healing, and ultimately poor functional outcome.

While a detailed discussion of extremity fractures falls outside the scope of this chapter, certain basic principles may be universally applied. Splinting a fracture improves pain control, minimizes secondary soft tissue damage, and diminishes bleeding from the soft tissues and bone edges. Materials for splinting are either cardboard or plaster constructs. Femoral shaft fractures may be associated with significant blood loss into the soft tissues and should be addressed with appropriate resuscitative measures, including transfusion of blood as necessary. Patients with bilateral femur fractures may present with shock, even in the absence of other injuries. Neurovascular status should also be reassessed and the findings documented before and after manipulation of the injured extremity. Open fractures are potentially limb-threatening injuries. Treatment involves prompt operative debridement of devitalized tissue, copious irrigation to remove dirt and other contaminants, fracture reduction, and administration of broad-spectrum intravenous antibiotics.

Dislocations should be splinted in place for transport. Reduction of the dislocation should be done as soon as possible. Imaging is indicated before reduction to rule out an associated fracture that might impede reduction. Prolonged dislocation can cause traction injury to nearby nerves and vessels and thus significant morbidity.

Compartment syndrome may occur after blunt or penetrating trauma in any extremity. It is the result of soft tissue edema and hemorrhage. When this swelling occurs in an unyielding fascial compartment, interstitial pressure rises. In the initial phases, this increase in pressure may diminish venous capillary outflow and worsen cellular injury, resulting in further swelling and interstitial fluid accumulation. If left uncorrected, compartment syndrome may result in permanent nerve injury or muscle necrosis that may necessitate amputation. The muscular damage associated with compartment syndrome may lead to rhabdomyolysis and result in myoglobinuria. Early signs of compartment syndrome include pain, paresthesia, and diminished sensation. The affected compartment is typically swollen and tense. Diminished pulses are late finding and

often associated with irreversible ischemia. The diagnosis is typically made by history and physical examination findings. Direct measurement of compartmental pressures may be accomplished with commercially available devices when the diagnosis is equivocal. In brain-injured or comatose patients, direct measurement of compartmental pressures should be performed. Treatment is prompt fasciotomy of all the involved compartments. Fasciotomy allows the injured muscle to swell without concomitant increases in pressure. Perfusion is maintained, and secondary damage is minimized. Compartment syndrome may occur in any extremity, but is most commonly associated with crush injuries of the calf, with or without bony fractures.

Rhabdomyolysis and subsequent myoglobinuria may develop after significant muscular injury or in the setting of compartment syndrome. Myoglobin is nephrotoxic and precipitates in the acidic milieu of the renal tubules. Treatment involves aggressive hydration with isotonic intravenous fluids. Alkalinization of the urine with intravenous sodium bicarbonate and osmotic diuresis with mannitol are adjunctive measures. Debridement of all necrotic tissue is mandatory to eliminate rhabdomyolysis causing myoglobinuria.

TRAUMA IN PREGNANCY

The leading causes of injury among pregnant women are transportation related, falls, and assault. Motor vehicle collision is the most common mechanism resulting in fetal death, followed by firearms, and then falls. Pregnant women between 15 and 19 years of age are at greatest risk for trauma-related fetal demise.

Young pregnant women also sustain injuries as a result of being assaulted. It is estimated that 10% to 30% of women are physically abused during pregnancy, and of these 5% are severe enough to result in fetal death. Thus, it is mandatory for all members of the health care team to be versed in recognizing the signs and symptoms of physical abuse.

The priorities for treatment of the pregnant patient are the same as those for the nonpregnant patient. Prevention of hypotension when the patient is supine is accomplished by repositioning to displace the uterus off the vena cava and aorta while maintaining alignment of the spine. This can be accomplished by three simple maneuvers: placing the patient in the left lateral decubitus position, the right lateral decubitus position, or the knee-chest position when supine. Alternatively, the uterus can be manually displaced to the patient's left side. Since the physiologic hypervolemia of pregnancy may mask the early signs of shock, early crystalloid resuscitation should be initiated even in the normotensive patient. The secondary survey should include a prenatal history and associated comorbid factors. A urine pregnancy test should be obtained in all injured women of childbearing age, and, when positive, early obstetrical consultation is recommended.

Abdominal examination may reveal evidence of uterine rupture because fetal parts may be palpable in this circumstance. A speculum examination should be performed followed by the bimanual examination only if there is no evidence of vaginal bleeding. The examination focuses on the following: vaginal blood, ruptured amniotic membranes, active contractions, a bulging perineum, and an abnormal fetal heart rate or rhythm. Drainage of cloudy white or green fluid from the cervical os is indicative of ruptured membranes. This is an obstetrical emergency requiring urgent cesarean section. Bloody amniotic fluid is indicative of either placental abruption or placenta previa. When this occurs during the first trimester, there is a great risk of spontaneous abortion.

Rh typing is essential in the pregnant trauma patient. The Rh antigen is well developed by 6 weeks of

gestation, and as little as 0.001 mL of fetal blood can cause sensitization of the Rh-negative mother. Therefore, all Rh-negative women should receive Rho (D) immune globulin, unless the injury is minor and remote from the uterus.

In cases of severe trauma in late term pregnancy, perimortem cesarean section may be necessary. This maneuver may be considered in cases of impending or actual maternal cardiac arrest; fetal survival has been reported when performed <4 minutes after loss of maternal vital signs.

PEDIATRIC TRAUMA

Pediatric trauma is the number one cause of death of children, as well as the number one cause of permanent disability in those under 14 years of age. In children over 1 year and under 14 years of age, motor vehicle collisions cause 47% of all pediatric deaths related to injury. Drowning is the second most frequent cause of injury-related death in children, followed by thermal injury.

Although the resuscitation priorities (ABCDE algorithm) are the same for children as for adults, anatomic and physiologic differences require modifications to the approach. Assessment of the child's airway is the first step. Most children do not have preexisting pulmonary disease; thus a room air oxygen saturation <90% generally indicates ineffective gas exchange. If oxygenation is difficult, then a pneumothorax or aspiration should be considered. In the injured child, hyperventilation is common after traumatic brain injury or shock. With either condition, intubation and mechanical ventilation is appropriate. The injured child who is combative because of hypoxia or emotional distress may also need to be intubated to facilitate further diagnostic testing. A chest x-ray should be obtained to confirm the correct position of the endotracheal tube since a right mainstem intubation is a common complication. The Broselow Pediatric Resuscitation Measuring Tape has become the standard for determining height, weight, and the appropriate size for resuscitative equipment and medication dosing in children. This device is placed on the bed next to the child, and the height measurement allows estimation of weight for dosing of medications and other therapeutic maneuvers.

Age-specific hypotension is an indication for volume resuscitation of the injured child. Cardiovascular compensation by tachycardia and vasoconstriction will maintain BP in the child who has had significant blood loss. Therefore, a normal BP does not connote a normal circulating blood volume. A child's blood volume is approximately 8% of body weight, or 80 mL/kg. Clinical signs of decreased organ perfusion in conjunction with altered mentation are the classic findings of hemorrhagic shock. Initial resuscitation is begun with 20 mL/kg of an isotonic crystalloid solution, such as 0.9% normal saline, or lactated Ringer's solution. If there is no improvement in perfusion after a second bolus of crystalloid, then a 10 mL/kg bolus of either cross-matched or O-negative packed red blood cells should be administered.

Hypothermia is common in the injured child and may occur at any time of the year. The response to hypothermia includes catecholamine release, with an increase in oxygen consumption and metabolic acidosis. Hypothermia and acidosis may then contribute to posttraumatic coagulopathy. The rate of cooling and subsequent hypothermia can be reduced by warming the room (>37°C), using warmed intravenous fluids and blood (39°C), heated air-warming blankets, and external warmed blankets during the initial resuscitation.

In a child, the comparatively thin abdominal wall musculature and flexible rib cage provide relatively little

protection for the abdomen from blunt injury, and thus abdominal injuries are common in children. In addition to physical examination, adjunctive tests include FAST and CT scan. CT imaging of the head, chest, abdomen, and pelvis are the accepted diagnostic radiologic studies of choice in the hemodynamically stable children. In the hemodynamically normal children, the vast majority of solid organ injuries can be managed without surgical intervention. As in adults, hollow viscus perforation should be managed by prompt surgical repair.

TRAUMA IN THE ELDERLY

The elderly population (age ≥ 65 years) is the fastest growing age group in the United States. Injury is the fifth leading cause of death in the elderly. Within this group, 42% reported some type of long-lasting condition or a disability. Of those aged 65 to 74, a third reported at least one disability; that number climbs to 72% in people 85 years of age and older.

Common injury mechanisms in the geriatric population include falls, motor vehicle collisions, automobile versus pedestrian collisions, assaults, and burns. Motor vehicle collision victims over the age of 85 have a fatality rate that is seven to nine times higher than that of younger adults. Adult pedestrian injuries are more common in lower socioeconomic groups who are more likely to travel by walking. The slower pace and restricted mobility associated with aging result in the elderly pedestrian requiring longer times to cross a street, which places them at higher risk for being struck by oncoming vehicles.

Personal violence is increasing as a cause of injury in the elderly. In the United States, 5% of all homicides involve victims age 65 and older. The overall incidence of abuse in elderly patients is estimated to be 2% to 10% and should always be considered when caring for the geriatric patient. Substance abuse also should be considered in the elderly. Consideration of causes of altered mental status should include brain injury, stroke, delirium, dementia, or intoxication.

Elderly trauma patients have higher injury-related mortality when compared with younger patients. Much of this is due to reduced function in all organs that occurs with aging and also the increased incidence of comorbid conditions. The prevalence of preexisting conditions increases with age and can be as high as 80% in those over 95 years.

The most frequent comorbidities in the elderly involve the cardiovascular system. These diseases compromise the older trauma patient's ability to respond to hypovolemia. Rather than mounting a tachycardia and increase in cardiac output, there is an increase in systemic vascular resistance resulting in a falsely reassuring BP. In fact, a normal BP in an elderly trauma victim frequently corresponds to profound shock when perfusion is assessed using systemic markers such as serum lactate and base deficit. Cardiac physiology is also affected by medications prescribed for hypertension and arrhythmias.

Aging also affects pulmonary function. There is a decrease in the alveolar surface area that reduces the surface tension and thus gas exchange and forced expiratory flow. Gross anatomic changes in the thorax of the elderly include the development of kyphosis, which results in a reduction of the transverse thoracic diameter. The loss of bone density is associated with an increased rigidity of the chest wall. Chest wall compliance decreases with age, resulting in increased work of breathing. In elderly women, osteoporosis increases the risk for rib fractures and pulmonary contusion. Age has been shown to be the strongest predictor of outcome and

is directly proportional to mortality in patients with multiple rib fractures.

In the geriatric patient, the initial GCS score may be less reliable and more reflective of chronic disease of the central nervous system or systemic disease. A significant traumatic brain injury can result from apparently minor trauma because of the changes with aging of the meninges and a reduction in brain volume. Thus, any elderly patient with a change in mental status should prompt a thorough evaluation for traumatic brain injury, including a noncontrast CT scan of the head. In addition, many elderly patients are prescribed anticoagulants. Otherwise minor head injuries may become devastating intracranial hemorrhages in the anticoagulated patient. Morbidity and mortality are reduced by prompt correction of coagulopathy.

Renal function begins to deteriorate at the age of 30. The number of functioning nephrons decreases by 10% per decade, whereas the remaining functional units hypertrophy. Glomerular filtration rate begins to decrease at 50, declining by 0.75 to 1 mL/minute/year.

Traumatic injury in the elderly is more likely to produce bowel and mesenteric infarction. The diagnosis of an intraperitoneal injury by physical examination is less reliable. Gastrointestinal tract wounds are associated with a 3- to 4-fold increase in mortality when compared with younger cohorts.

Cell-mediated immunity is diminished with a decrease in peripheral T-cell count and function. The antibody response to stimuli is depressed, and this places the elderly at increased risk for infection. With severe trauma they may be more prone to the development of the MODS.

Normal thermoregulatory mechanisms become less responsive with aging. Cutaneous vasoconstriction and shivering are less effective, placing the elderly at increased risk for development of hypothermia in cold environments, and after significant volume loss. Efforts to prevent hypothermia must be initiated in the prehospital setting.

SUGGESTED READINGS

- Centers for Disease Control and Prevention. Injury Prevention and Control. *Ten leading causes of death and injury*. <https://www.cdc.gov/injury/wisqars/LeadingCauses.html>. Accessed August 6, 2018.
- Centers for Disease Control and Prevention. National Center for Health Statistics. *Mortality in the United States*. 2016. <https://www.cdc.gov/nchs/products/databriefs/db293.htm>. Accessed August 6, 2018.
- Chang R, Holcomb JB. Optimal fluid therapy for traumatic hemorrhagic shock. *Crit Care Clin*. 2017;33(1):15–36.
- Holcomb JB, Tilley BC, Baraniuk S, et al. Transfusion of plasma, platelets, and red blood cells in a 1:1:1 vs a 1:1:2 ratio and mortality in patients with severe trauma: the PROPPR randomized clinical trial. *JAMA*. 2015;313(5):471–482.
- Stocchetti N, Taccone FS, Citerio G, et al. Neuroprotection in acute brain injury: an up-to-date review. *Crit Care*. 2015;19:186.

Sample Questions

Questions

Choose the best answer for each question.

1. A 43-year-old woman unbelted driver was involved in a motor vehicle collision into a tree. She was noted to have extensive facial injuries including fractures to the midface and mandible with bleeding in the airway. She does not open her eyes, she moans to deep stimulation, and she has extensor flexion of her extremities on noxious stimulation. Her oxygen saturation is 90% to 92%. The optimal management of her airway is
 - A. nasotracheal airway.
 - B. orotracheal airway.
 - C. fiberoptic nasal intubation.
 - D. endotracheal intubation.
 - E. surgical cricothyroidotomy.

2. A 65-year-old man is struck by a car while riding a moped. On arrival, his respiratory rate is 18/minute, his heart rate is 95 beats/minute, and his BP is 78/54 mm Hg. His oxygen saturation is 93%. He complains of chest pain and shortness of breath, and he has right chest wall tenderness and decreased breath sounds. He moves all his extremities to command. The most likely cause of his hemodynamic instability is
 - A. neurogenic shock.
 - B. cardiogenic shock.
 - C. hemorrhagic shock.
 - D. distributive shock.
 - E. obstructive shock.

3. A 23-year-old man is brought in by EMS after a fall off his roof. He presents unresponsive, with a heart rate of 40 beats/minute and a BP of 165/90. His GCS is 3. His physical exam shows a laceration to his right scalp, bruising of his chest wall, a nontender, nondistended abdomen, and deformity of his right forearm. His FAST exam is positive. The next step of his management should be
 - A. endotracheal intubation.
 - B. administration of an antihypertensive agent.
 - C. resuscitative thoracotomy.
 - D. CT scan of his head.
 - E. exploratory laparotomy.

4. A 70-year-old woman is brought in after a fall down a flight of stairs. She is disoriented to time and place, is somnolent, and complains of neck and back pain. She cannot feel or move her lower extremities. She localizes to pain her upper extremities. Her heart rate is 46 beats/minute, and her BP is 75/34 mm Hg. This patient most likely has
 - A. high cervical spine injury.
 - B. low cervical spine injury.
 - C. high thoracic spine injury.
 - D. low thoracic spine injury.

E. lumbar spine injury.

5. A 38-year-old unbelted male driver is involved in a head-on motor vehicle collision and is brought in to the ED, with a heart rate of 95 beats/minute and BP of 65/28 mm Hg. He is awake and anxious, complaining of shortness of breath and chest wall tenderness. He has decreased breath sounds on the right, bruising across his chest, and chest wall tenderness. The next step should be
- A. orotracheal intubation.
 - B. nasotracheal intubation.
 - C. ED thoracotomy.
 - D. chest tube placement.
 - E. needle thoracostomy.

Answers and Explanations

1. Answer: B

Establishment of an airway can be challenging in patients with complex facial injuries. Owing to her injuries, this patient requires immediate placement of a secure airway. Nasal instrumentation and intubation should be avoided because of the concern for a skull base fracture. Endotracheal intubation should be the initial modality for establishing an airway. Emergent surgical cricothyroidotomy may be required if orotracheal intubation is unsuccessful. For more information on this topic, please see the section on Airway.

2. Answer: C

After traumatic injuries, hemorrhage accounts for the majority of cases of persistent hypotension. The patient in this scenario does not present with signs or symptoms of neurologic injury that would suggest a cause for neurogenic shock. While cardiogenic shock is possible, hemorrhagic shock from a hemothorax is the more likely diagnosis. For more information on this topic, please see the section on Circulation.

3. Answer: A

The constellation of hypertension and bradycardia with a slow respiratory rate is suggestive of a Cushing reflex because of increased intracranial pressures. Immediate establishment of an airway with immediate head CT scan is essential. Management of hyperventilation, elevation of the head, administration of mannitol, and surgical decompression may be required. For more information on this topic, please see the section on Head Injury.

4. Answer: C

The combination of bradycardia and hypotension in a patient with suspected spinal injury is concerning for neurogenic shock due to loss of sympathetic vasomotor tone. Cervical and high thoracic spinal injuries can cause neurogenic shock. This patient shows no deficits consistent with cervical spine injury; therefore, a high thoracic injury is the most likely etiology. For more information on this topic, please see the section on Injuries of the Spine and Spinal Cord.

5. Answer: E

This patient presents with hypotension with a probable tension pneumothorax. Immediate decompression with needle thoracostomy is required. Chest tube placement will be needed after decompression but requires more time to perform in a patient in extremis. Establishment of an airway is not required, and in the setting of tension pneumothorax, administration of sedation and paralytics can worsen hypotension. In the presence of vital signs, ED thoracotomy is not indicated. For more information on this topic, please see the section on Breathing.

Burns

Anthony Baldea, Jong Lee, and Tina Palmieri

Major burn injury is considered by many to be one of the most horrifying of all injuries, a perception that is all too often correct. To patients, acute burns are the “ultimate agony,” and the long-term consequences of burn injury present enormous psychological, social, and physical challenges to meaningful recovery. Burn treatment is long term, labor intensive, both physically and psychologically challenging. Burn injury encompasses virtually every facet of surgical care. As such, major burn injury is often used as a paradigm for the most severe physiologic derangements that can accompany trauma.

Burns are also a major public health problem. In the United States, more than 450,000 patients seek medical attention for burns every year. Over 3,700 people die every year of burn-related injuries, primarily from house fires, and about 40,000 patients are hospitalized. In addition, several recent disasters, both nationally and internationally, have involved major fires with subsequent burn injuries. This chapter presents basic burn pathophysiology and practical guidelines for the treatment of acute burns.

A note on illustrations: Burns are uniquely *visual* injuries, and the ability to assess burns by sight is an essential skill both for planning initial burn care and for making decisions about such things as the need for surgery, the presence of infection, and the extent of scarring. Clinicians who cannot assess burn extent and depth accurately often make significant errors in burn evaluation and treatment. For that reason, familiarity with the appearance of burn injuries is an important objective of this chapter.

PATHOPHYSIOLOGY OF BURN INJURY

The skin can be injured by a variety of agents, including direct heat from flames or scalding liquids, contact with hot objects or corrosive chemicals, and electrical current. Burns are classified according to the depth of injury. Figure 10-1 shows these injuries in relation to the structures of the skin, knowledge of which will help the reader understand the physiologic effects of burns of various depths, and the findings seen on examination.

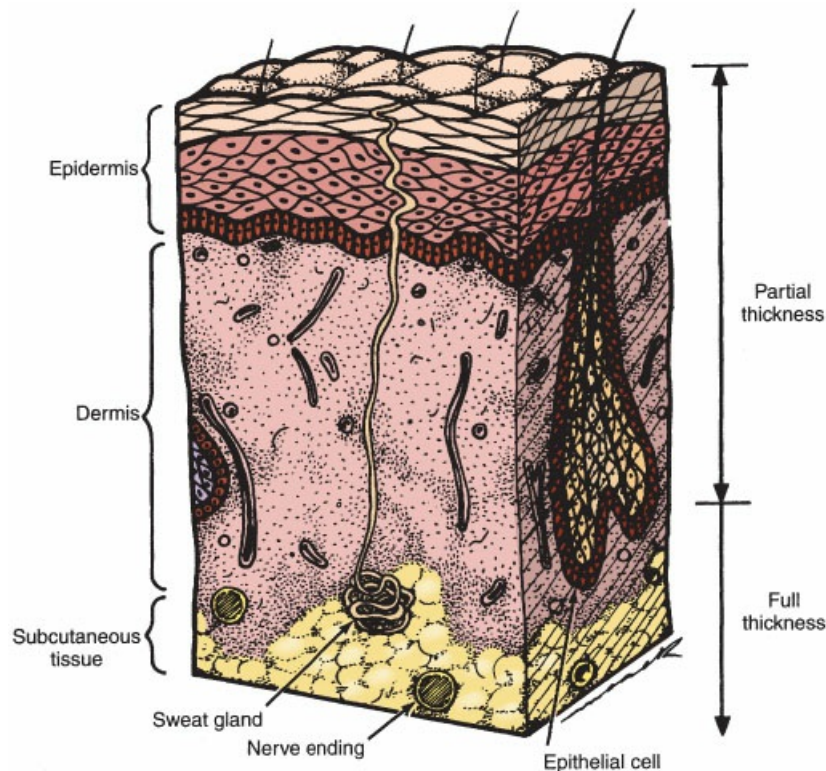

Figure 10-1 Anatomy of the skin showing major skin structures and their relation to partial and full-thickness burns. Epithelial cells make up the lining of hair follicles and sweat glands, and these structures penetrate deeply into—sometimes through—the dermis. Even very deep partial-thickness burns can heal if these “epidermal appendages” survive. Dermal capillaries and nerve endings also reside in the deep dermis and survive most partial-thickness burns.

Epidermal burns (“first-degree burns”) involve only the epidermis. Within minutes of injury, dermal capillaries dilate, so that these burns present as red, moderately painful areas that blanch with direct pressure, indicating the continued presence of dermal perfusion. Blistering is absent from true epidermal injuries, and the initial erythema usually resolves within a few hours. Epidermal burn injuries are limited in their physiologic effects, and even extensive burns usually require only supportive care, which consists of pain control (oral analgesics), adequate oral fluids, and application of a soothing topical compound such as neomycin sulfate ointment to prevent infection. Healing occurs within a few days because the injured epidermis peels off, revealing new skin beneath. Because scarring occurs in the dermis, epidermal burns do not form the scar tissue. Sunburns are often limited to the epidermis, although deeper injuries can result.

Partial-thickness burns (“second-degree burns”) extend into but not through the dermis. These injuries vary greatly in both appearance and significance, depending on their exact depth. Superficial partial-thickness burns (Figure 10-2) typically present with reddened skin that forms distended blisters comprised of epidermis and filled with proteinaceous fluid that escapes from damaged capillaries. The underlying dermis is moist, blanches on direct pressure, and is usually very painful, because cutaneous nerves, which reside in the deeper dermis, are intact.



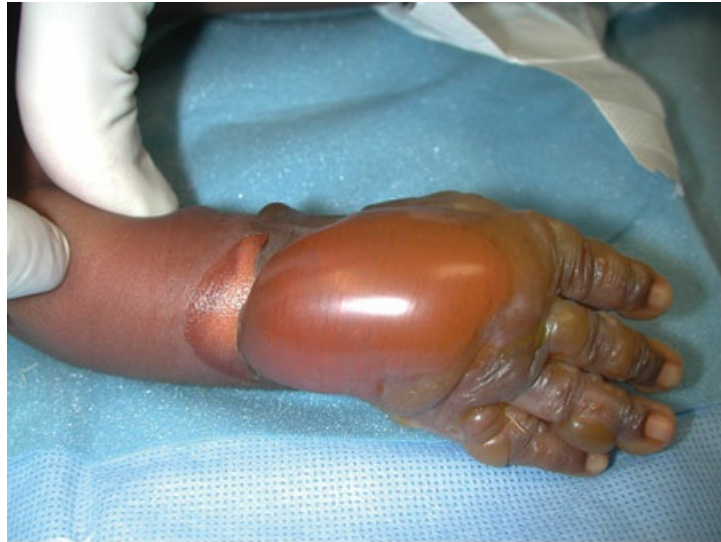

A



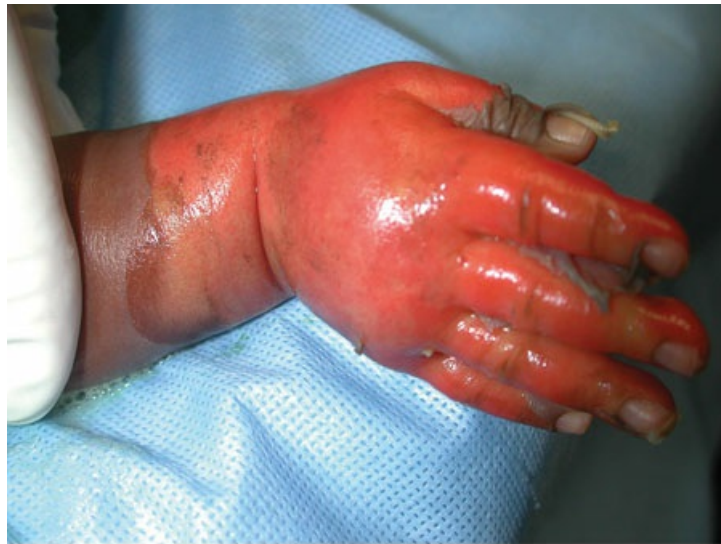

B

Figure 10-2 Superficial partial-thickness burns that occurred when this child reached into a pot of hot water. **A**, Distended, fluid-filled blisters that are characteristic of superficial injuries (deeper burns will form blisters, but usually they do not contain much fluid). **B**, After debridement of blisters, the underlying dermis is bright red, moist, and painful, and blanches readily with direct pressure. Removing blisters from these wounds is uncomfortable, but facilitates wound care. In addition, the removal of blistered skin permits a more accurate assessment of burn extent and depth.

Deep partial-thickness injuries look very different from more superficial burns. Coagulation necrosis of the upper dermis often gives these wounds a dry, thickened texture. Erythema is often absent, and these wounds may be a variety of colors but are most often waxy white. Because epidermal appendages penetrate far into—sometimes through—the dermis, even a very deep dermal burn can heal if followed long enough. These wounds also vary in the amount of pain they produce; very deep wounds cause the destruction of many dermal nerve endings and are less painful than more superficial injuries. Such wounds heal badly, however, because damaged dermis does not regenerate; instead, it is replaced by the scar tissue, which is often rigid, tender, and

friable. For this reason, many deep dermal burns are best treated with an excision of the burned tissue and skin grafting. An example of a deep partial-thickness burn is illustrated by Figure 10-3.



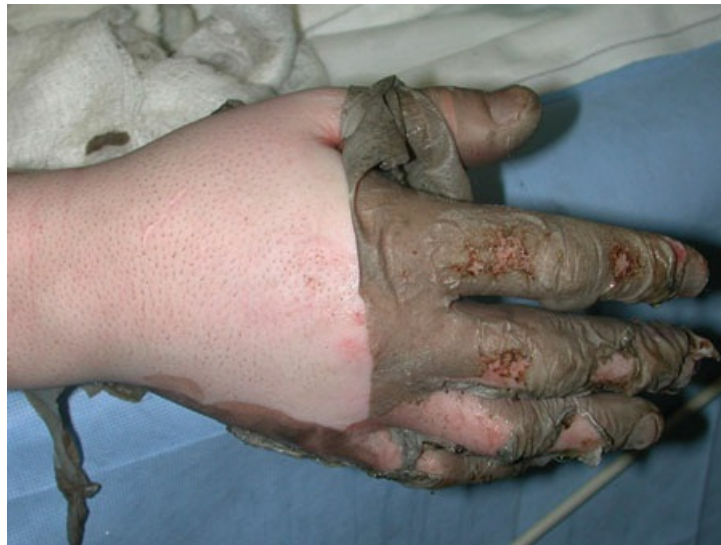

Figure 10-3 Partial-thickness injuries can vary greatly in appearance depending on the etiology and duration of exposure. This photograph shows a deep burn of the dorsal hand from an electrical flash injury. The epidermis is loose and slides off almost like a glove, revealing waxy white dermis, which has relatively little remaining sensation. Note that there is no fluid beneath the blistered epidermis.

During the first 24 to 48 hours after injury, burn wounds develop a coating of dead tissue, coagulated serum, and debris called eschar. The exact depth of partial-thickness burns is often difficult to judge, particularly after eschar forms. The appearance of the wound changes dramatically as eschar develops and again as it separates during wound healing. Superficial partial-thickness burns should demonstrate eschar separation within 10 to 14 days, revealing punctate areas of new epidermal growth called skin “buds,” which develop from the epidermal linings of hair follicles and sweat glands (Figure 10-4). Burns of “indeterminate” depth—those that have some features of both partial-and full-thickness injuries—can often be treated conservatively for 10 to 14 days; wounds that remain unhealed should undergo grafting.



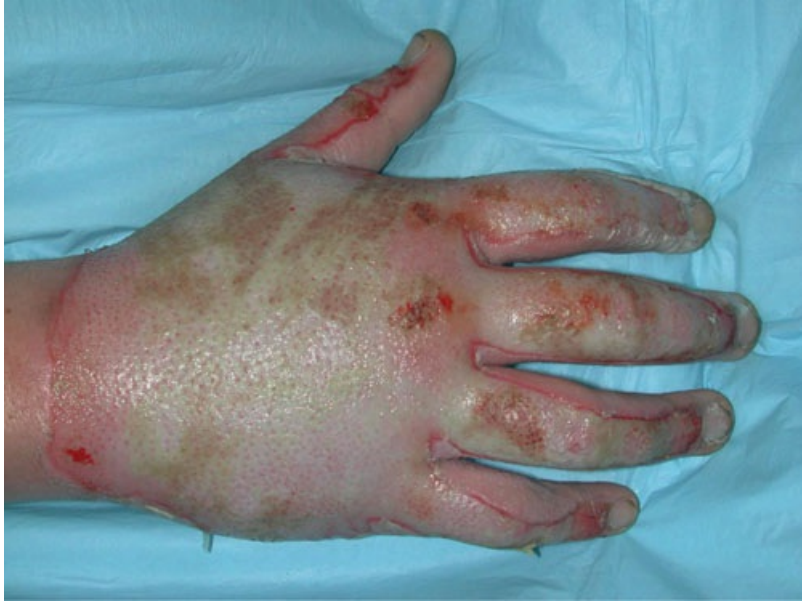

Figure 10-4 This burn of the dorsal hand is about 10 days old. Areas of different burn depth are apparent. There is still some fairly solid eschar over the dorsal hand and fingers, but eschar has separated over the proximal (wrist) edge, revealing pink healing tissue. Regularly spaced, small, darker-red spots are epidermal appendages (“skin buds”), where epidermis is growing upward from hair follicles. The appearance of uniform skin buds indicates that the wound will heal reliably within about 14 days.

Full-thickness burns (“third-degree burns”) occur when all layers of the skin are destroyed. These wounds are usually covered with dry, avascular coagulum, which is relatively insensate due to the destruction of nerve endings. The wound surface may be almost any color, from waxy white in the case of chemical burns, to a completely black, charred surface from flame injury. Full-thickness scald burns are often a dark cherry red color, but the surface is dry and does not blanch with pressure. In addition, as dermal proteins are coagulated, they contract, often forming a tight, tourniquet-like constriction, which can cause circulatory compromise in the extremities. Very small, full-thickness burns can heal by contraction, but larger injuries require skin grafting because even the deepest epidermal appendages are destroyed. Figure 10-5 illustrates the appearance of full-thickness burns, which can be very dramatic. An additional category of burn injury, termed “fourth-degree” burns, is sometimes used to describe injuries that extend to the bone.



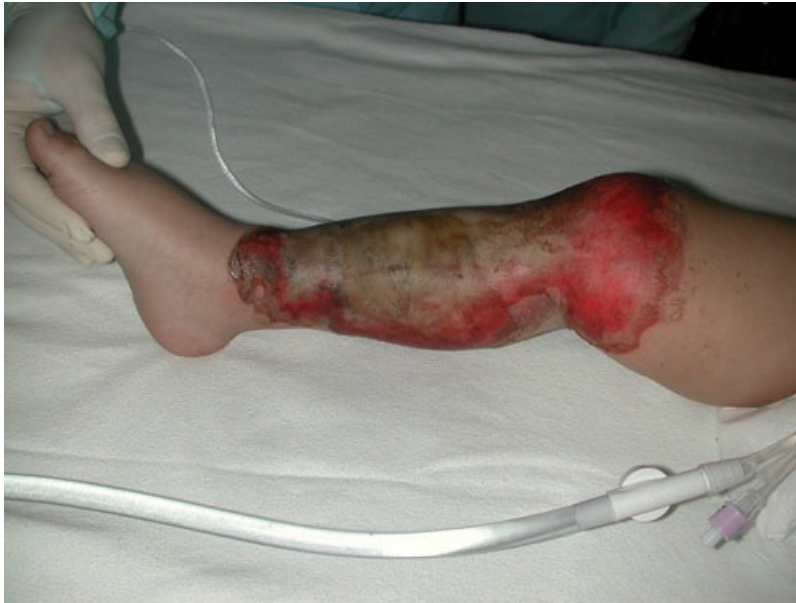

Figure 10-5 Full-thickness burn of the leg. This little boy was playing with matches and gasoline, and ignited his paint leg. The wound is a variety of colors, from dull white to black, but almost the entire wound is dry, leathery, and insensate. The contraction of dermal proteins, causing a tourniquet-like effect, is apparent.

PATHOPHYSIOLOGY OF INHALATION INJURY

Inhalation injury is a unique complication of injury from flames and smoke that is an important facet of burn treatment. Although inhalation injury is often less apparent than other manifestations of burn injury on initial presentation, it can cause severe morbidity and mortality that may overshadow those of cutaneous burns. These injuries most commonly occur during a fire in an enclosed space, so detailed information regarding the location of the patient during the fire is a critical point in the history. The treatment of inhalation injury is largely supportive. Endotracheal intubation to secure the swelling airway is mandatory. Ventilator support with positive end-expiratory pressure (PEEP) is most helpful in combating the airway collapse.

Inhalation injury can present in three different ways in burn patients. First, patients exposed to large amounts of toxic smoke frequently present with *carbon monoxide (CO) poisoning*. CO poisoning is a common cause of immediate death in patients injured in building fires, and often accounts for the majority of deaths in mass casualty incidents. CO is produced from an *incomplete* combustion of normal household items such as wood and cotton. CO competitively binds to oxygen receptors on the hemoglobin molecule to produce carboxyhemoglobin (COHb), which cannot transport oxygen. The tissue delivery of oxygen consequently decreases and severe hypoxia ensues. Oxygen-enriched tissues, such as the heart and brain, are the most vulnerable. At low levels, CO poisoning is initially asymptomatic, but as the COHb level rises, symptoms increase. CO poisoning is particularly deadly because of its tendency to impair mental function. The patient will initially experience headache, progressing to dizziness, weakness, and syncope. In the later stages, coma, seizures, and death result (see Table 10-1). CO poisoning should be strongly suspected in any patient who presents with altered mental status following exposure to smoke. Remember that pulse oximetry is not accurate in detecting CO poisoning; an arterial blood gas with direct measurement of hemoglobin saturation must be obtained to detect CO toxicity.

TABLE 10-1 Signs and Symptoms at Various Concentrations of Carboxyhemoglobin

COHb Concentration (%)	Symptoms
0–10	None (normal value may range up to 10% in smokers)
10–20	Tightness over forehead, mild headache, dilation of cutaneous blood vessels
20–30	Headache and throbbing in the temples
30–40	Severe headache, weakness, dizziness, dimness of vision, nausea, vomiting, and collapse
40–50	As above; syncope, increased pulse, and respiratory rate
50–60	Syncope, tachycardia, tachypnea, coma, intermittent seizures, Cheyne–Stokes respirations
60–70	Coma, intermittent seizures, depressed cardiac and respiratory function, possible death
70–80	Bradycardia, slow respirations, death within hours
80–90	Death within an hour
90–100	Death within minutes

COHb, carboxyhemoglobin.

Reprinted from Einhorn IN, National Institute of Environmental Health Sciences, and Schulte JH, *Heldref Publications*; and Herndon DN. *Total Burn Care*. 3rd ed. Philadelphia, PA: Saunders Elsevier; 2007:250. Copyright © 2007 Elsevier. With permission.

The treatment of CO poisoning should consist of ventilation with 100% oxygen, and must begin as soon as possible, ideally before the patient reaches the hospital. Endotracheal intubation may be needed both to protect the impaired airway and to adequately deliver such high levels of oxygen. If a more rapid decrease in COHb concentration is deemed necessary (usually because of acute neurologic symptoms), hyperbaric oxygen therapy (HBO) may be used. HBO works by providing higher concentrations of oxygen to compete with CO for hemoglobin binding. Oxygen administered at three atmospheres of pressure produces a PaO₂ as high as 1,500 mm Hg. This provides a significant amount of dissolved oxygen for immediate use and reduces the half-life of COHb from about 80 minutes at one atmosphere of pressure down to about 20 minutes. Appropriate equipment and personnel are required to perform hyperbaric therapy, and its use must be prioritized with other important aspects of care for acutely burned patients, including fluid resuscitation.

Burn patients may also present with *upper airway injury*. Unlike other forms of inhalation injury, which are chemical injuries, upper airway injury is produced by heat. Flash burns and explosions may produce instantaneous deep burns of the face and oropharynx, which lead to rapid, life-threatening airway edema. Swelling occurs progressively over the 24 hours following injury, and facial/airway edema can arise very precipitously. Massive facial swelling can accompany scald or chemical burns even in the absence of flames or smoke. Figure 10-6 illustrates this process. The assessment of airway patency and swelling is an important component of the initial evaluation of every burn patient (see Figure 10-6). Early endotracheal intubation is essential to support the airway during acute care of these patients.



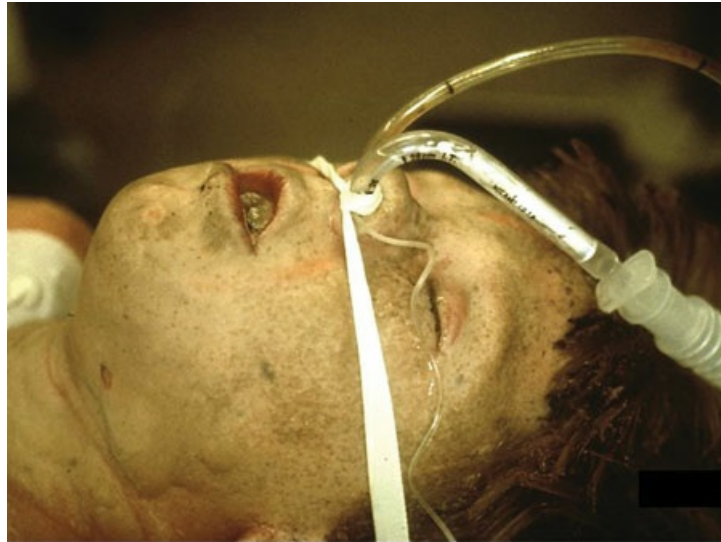

A



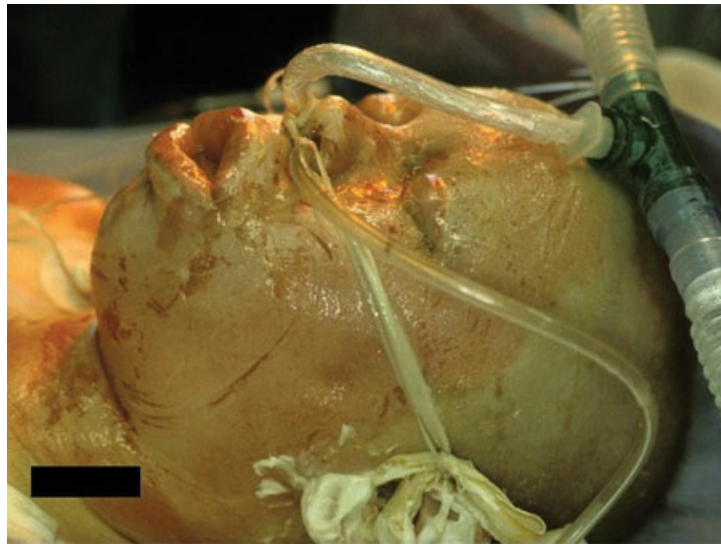

B

Figure 10-6 This young man suffered an extensive burn injury from a glass explosion. **A**, About 45 minutes after injury. He has extensive deep burns of the face, which are indicated by the grayish, dry skin and charring about the lips. Although he was breathing normally, prophylactic intubation was performed. **B**, A few hours after the first photo. He has massive facial edema affecting his lips, eyelids, and neck. Without an endotracheal tube, it is likely that his airway would occlude. In treating extensive burns of this nature, it is important to consider intubation early, before an evidence of airway compromise develops. Also note that this patient has been nasally intubated. These are old photos; nasal intubation is rarely used today.

Patients who inhale significant quantities of smoke can suffer *lower airway injuries*, the so-called “true” inhalation injury. Cotton, wood, and paper are the most abundant fuels burned during a house/building fire. Large amounts of CO, formaldehyde, formic acid, cyanide, and hydrochloric acid are produced from the incomplete combustion of these materials. The inhalation of toxic compounds causes severe damage to the mucosal cells of the airway. Cyanide, generated as a byproduct of burning plastics, has been reported as a cause of death following smoke inhalation. The hallmark of cyanide toxicity is a persistent metabolic acidosis

that is not responsive to fluid resuscitation. The treatment is the administration of hydroxocobalamin, which turns urine a dark purple color. In smoke inhalation injury, the dead/damaged lung parenchyma cells slough, producing plugging, segmental collapse, and bronchiectasis. Pneumonia can occur in multiple lung segments in these patients. However, this cascade of events often takes several days to develop; symptoms may be completely absent for the first 24 to 48 hours of care, so a high index of suspicion is critical for the detection and timely treatment of these injuries. The performance of fiberoptic bronchoscopy is an important part of the initial evaluation of patients trapped in enclosed spaces.

INITIAL CARE OF THE BURN PATIENT

Burn patients should be considered victims of multiple trauma, and many of the same treatment priorities and algorithms apply to their care as to other trauma patients. It will be assumed that the reader is familiar with the principles of Advanced Trauma Life Support outlined in Chapter 9; this chapter on burns focuses on the aspects of care that are unique to burn injuries.

Stop the Burning Process

A unique problem of burn trauma is the tendency for burns to continue producing tissue damage for minutes to hours after the initial burn has occurred. This process can further injure the patient as well as endanger medical personnel. For example, placing an oxygen mask on a victim of flame injury runs the risk of reigniting smoldering clothing. Stopping the burning process before proceeding with any other measures is critical. Flame burns should be extinguished completely by dousing with water, smothering, or rolling patients on the ground. Hot liquids—especially viscous liquids like tar or plastics—can remain hot enough to burn for some time; they should be cooled immediately with cool water or moist compresses. Once cooled, such compounds can then be left in place on the patient if necessary. Caustic chemicals must be diluted immediately and completely with copious amounts of water. In recent years, widespread concern over possible acts of terrorism and mass casualty incidents involving toxic chemicals has heightened awareness of the need to decontaminate patients thoroughly both to protect the care team and to spare victims further harm.

Victims of electrocution can themselves conduct current to rescue workers. Such patients cannot be approached until the source of current is shut off.

Primary Survey

The primary survey is a quick examination designed to detect and treat immediately life-threatening conditions, beginning with the evaluation of *airway, breathing, and circulation* (the ABCs). In performing the primary survey in burn victims, special attention should be paid to the possible existence of smoke *inhalation injury*, which is a major source of both immediate and long-term morbidity and mortality. As discussed previously, inhalation injury should be suspected whenever the patient has been exposed to smoke. All three types of inhalation injury—CO poisoning, upper airway swelling, and lower airway obstruction and hypoxemia—may be present simultaneously, or any of the three may occur alone. Even in the absence of smoke exposure, patients with severe facial burns can develop massive swelling that can lead to an obstruction of the supraglottic airway. Remember again that edema is progressive, and the signs of airway compromise

may be absent until several hours following injury; patients should be followed and reexamined regularly for this. Also during the primary survey, the examiner should note the evidence of circulatory compromise in extremities caused by severe edema and constricting burn wounds. See Chapter 9 for a more detailed review of the signs and symptoms of vascular compromise accompanying trauma to the extremities.

Resuscitation

Initial resuscitation of burn victims is similar to that of other patients. If injuries appear to be major, two large-bore lines placed intravenously should be secured. A Foley catheter should be placed to aid in resuscitation and blood drawn for laboratory studies. Formal calculation of fluid requirements should not be performed until after the secondary survey is completed. The performance of fluid resuscitation is an important ongoing part of the definitive treatment of burn injuries and will be discussed in detail in the following paragraphs.

Secondary Survey

All too often, the presence of a dramatic burn wound distracts the examiner from detecting other, more urgent injuries. In addition, the swelling, discoloration, and pain that accompany burns can obscure underlying abdominal tenderness, extremity fractures, or cyanosis. For these reasons, it is imperative that a comprehensive, head-to-toe exam of every burn patient be conducted. Only after completing the secondary survey should burns be debrided by removing blistered skin and washing the burn wound thoroughly. The location, extent, and depth of burn wounds should be documented. Two mechanisms exist for doing this. One, the “Rule of Nines” is performed by dividing the body into its component parts and assigning 9% of the total body surface area (TBSA) to each part. As an alternative, many providers use the Lund and Browder chart (Figure 10-7). These charts are used to calculate the total burn size, expressed as *percent total body surface area* (%TBSA). Only partial-thickness (second-degree) and full-thickness (third-degree) burn wounds should be included in this estimate of total burn size. An easy way to estimate small burns is to remember that the palm of the patient’s hand (with fingers) is approximately 1% of the body surface area (BSA). This estimate of burn size is used to guide fluid resuscitation, nutrition, and other aspects of care. Wounds should not be dressed with antibiotic creams or ointments, or wrapped with dressings, until a secondary assessment has been completed and the burn has been evaluated.

BURN ESTIMATE AND DIAGRAM
AGE vs AREA

Area	Birth 1 yr.	1-4 yr.	5-9 yr.	10-14 yr.	15 yr.	Adult	2°	3°	Total	Donor Areas
Head	19	17	13	11	9	7				
Neck	2	2	2	2	2	2				
Ant. Trunk	13	13	13	13	13	13				
Post. Trunk	13	13	13	13	13	13				
R. Buttock	2½	2½	2½	2½	2½	2½				
L. Buttock	2½	2½	2½	2½	2½	2½				
Genitalia	1	1	1	1	1	1				
R. U. Arm	4	4	4	4	4	4				
L. U. Arm	4	4	4	4	4	4				
R. L. Arm	3	3	3	3	3	3				
L. L. Arm	3	3	3	3	3	3				
R. Hand	2½	2½	2½	2½	2½	2½				
L. Hand	2½	2½	2½	2½	2½	2½				
R. Thigh	5½	6½	8	8½	9	9½				
L. Thigh	5½	6½	8	8½	9	9½				
R. Leg	5	5	5½	6	6½	7				
L. Leg	5	5	5½	6	6½	7				
R. Foot	3½	3½	3½	3½	3½	3½				
L. Foot	3½	3½	3½	3½	3½	3½				
TOTAL										

Cause of Burn _____

Date of Burn _____

Time of Burn _____

Age _____

Sex _____

Weight _____

BURN DIAGRAM

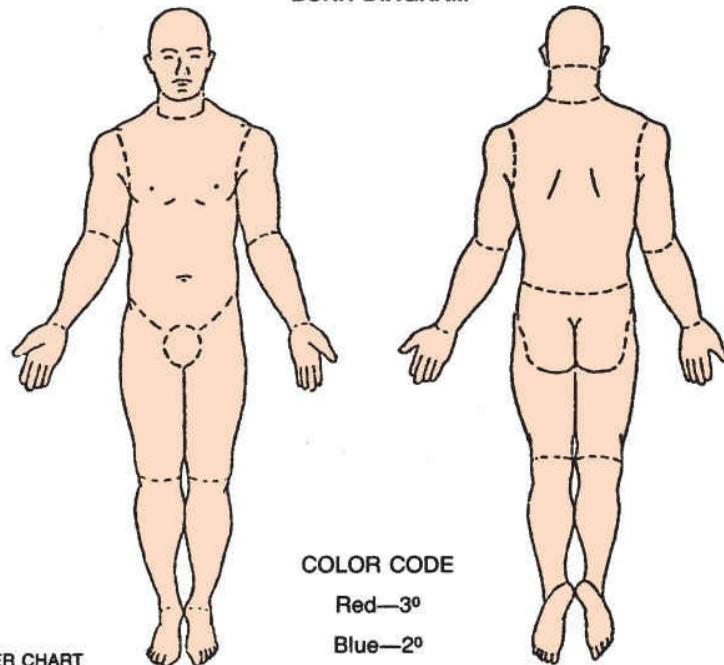

Figure 10-7 Lund and Browder chart. This diagram was developed during World War II to help document and estimate the extent of burn injuries. Following initial debridement, the examiner should draw the burn injuries on the figure, calculate how much of each body area is burned, and then add all areas to produce a total burn size. Inexperienced providers tend to overestimate burn size and underestimate depth. We hope that the

figures included with this chapter will help readers evaluate burn wounds more accurately.

Burn Center Referral

Over the past 50 years, specialized burn facilities have been developed to care for patients with serious burns. The American Burn Association and the American College of Surgeons have defined criteria for burn centers, similar to those developed for trauma centers. These criteria require that institutions maintain significant multidisciplinary expertise in all phases of burn treatment, and commit space, resources, and personnel to the care of patients with burns. In addition, specific guidelines for referral of patients to burn centers have been developed; these are contained in Table 10-2. The guidelines are widely used as standards for treatment. As a more general rule, surgeons who do not work in burn centers should treat only patients with burns they are experienced in treating and should consider consultation with a burn center for *any* questions regarding patient management.

TABLE 10-2 Criteria for Referral to a Burn Center

1. Partial-thickness burns >10% TBSA
2. Burns that involve the face, hand, feet, genitalia, perineum, or major joints
3. Third-degree burns in any age group
4. Electrical burns, including lightning injury
5. Chemical burns
6. Inhalation injury
7. Burn injury in patients with preexisting medical disorders that could complicate management, prolong recovery, or affect mortality
8. Any patient with burns and concomitant trauma (such as fractures) in which the burn injury poses the greatest risk of morbidity or mortality. In such cases, if the trauma poses the greater immediate risk, the patient's condition may be stabilized initially in a trauma center before transfer to a burn center. Physician judgment will be necessary in such situations and should be in concert with the regional medical control plan and triage protocols.
9. Burned children in hospitals without qualified personnel or equipment for the care of children
10. Burn injury in patients who will require special social, emotional, or rehabilitative intervention

TBSA, total body surface area.

Referral Criteria. American Burn Association. Advanced Burn Life Support Provider Manual. Chicago, IL: American Burn Association; 2005:76. Used with permission.

DEFINITIVE CARE OF BURN INJURIES

Following initial assessment, burn patients require treatment for a number of physiologic consequences of injury. Support for several different problems may be required simultaneously, although the importance and magnitude of these problems change at different times post burn. To help in organizing treatment priorities and protocols, many physicians divide burn care into three periods: *resuscitation*, *wound closure*, and *rehabilitation*. It should be emphasized, however, that these distinctions are somewhat artificial, that many aspects of care overlap, and that careful attention to the individual patient's needs is essential at all stages of

treatment.

Resuscitation Period

This period lasts for the first 24 to 48 hours following injury. Once an acutely burned patient has been evaluated and stabilized, as described previously, fluid resuscitation is the most important goal of initial treatment. Burn injury produces a loss of capillary integrity, which results in edema formation. With large ($\geq 15\%$ to 20% TBSA) injuries, capillary leakage becomes systemic, producing total body edema, and severely depleting circulating volume, a phenomenon known as *burn shock*. In general, patients with burns of 10% to 15% TBSA or greater require formal fluid resuscitation. These fluid losses can exceed those of any other injury or disease; truly remarkable amounts of fluid may be required for the successful resuscitation of patients with very large injuries.

A host of algorithms have been developed for burn resuscitation, but most successful regimens share several basic concepts. These are illustrated in Table 10-3, by the Consensus formula, a widely utilized, simple, and relatively generous resuscitation formula.

TABLE 10-3 Principles of Fluid Resuscitation for Burns: The Consensus Formula	
Principles	
A.	Resuscitation should consist primarily of isotonic crystalloid solution because it is inexpensive, readily available, and can be given in large quantities without harmful side effects.
B.	Because injured capillaries are porous to proteins for the first several hours after injury, colloid-containing fluids are not used initially.
C.	Resuscitation requirements are proportional to burn size and the patient's body weight.
D.	Edema formation is most rapid during the first hours after injury but continues for at least 24 hr. Therefore, half the calculated fluid is given in the first 8 hr following the burn.
E.	Formulas only tell you where to BEGIN resuscitation, which must then be guided by patient response: urine output, vital signs, and mental status.
Practice: The Consensus Formula	
A.	The formula: $2\text{--}4 \text{ mL lactated Ringer's} \times \text{body weight (kg)} \times \% \text{TBSA burns} = \text{total fluid for the first 24 hr}$.
B.	For the first 8 hr after injury, give half the total calculation.
C.	For the second and third 8 hr after injury, give one-fourth the total calculation.
Example	
A.	A 220-lb (100 kg) man is burned while filling the gas tank on his boat. He is wearing a swimming suit and is burned over all of both legs, his chest, and both arms. Calculated burn size is 65% TBSA.
B.	Calculated fluid requirements: The Consensus formula offers a range of options, from 2 to 4 mL/kg/%TBSA. Therefore, calculations range between the following:
	Minimum: $2 \text{ mL} \times 100 \text{ kg} \times 65\% \text{ TBSA} = 13,000 \text{ mL in 24 hr}$
	$= 6,500 \text{ in first 8 hr} = 812 \text{ mL/hr}$
	$= 3,250 \text{ mL in each of the second and third 8 hr} = 406 \text{ mL/hr}$

Maximum: $4 \text{ mL} \times 100 \text{ kg} \times 65\% \text{ TBSA} = 26,000 \text{ mL in 24 hr}$
$= 13,000 \text{ mL in first 8 hr} = 1,625 \text{ mL/hr}$
$= 6,500 \text{ mL in each of the second and third 8 hr} = 812 \text{ mL/hr}$
C. Adjust according to patient response.
1. You select an initial rate of 812 mL/hr on the basis of a calculation of 2 mL/kg/%TBSA. After 6 hr, the patient has received 4,872 mL of lactated Ringer's. Urine output, which was initially good, has fallen to 20 mL in the past hour. Heart rate is 132 beats/min and BP is 106/50 mm Hg.
2. At this point, you should increase the fluid rate, typically by about 10%–20%. All indications point to inadequate resuscitation.
3. You increase fluids by 20%, to 974 mL/hr. Two hours later, urine output again drops, to 15 mL/hr. Heart rate is 128 beats/min and BP is 98/52 mm Hg.
4. You should again increase fluids. Most experts would NOT consider the use of a diuretic at this point in time. Individual fluid requirements vary significantly, and this man appears to need more than the minimum requirements. Even if you had selected an initial rate of 1,625 mL/hr, your response to decreasing urine output should be the same—to increase fluids.
5. Three hours later, urine output has increased to 95 mL/hr. Heart rate has dropped to 90 beats/min and BP is 135/85 mm Hg.
6. You should now begin to decrease fluids by 10%–15% per hour, with continued attention to urine output and vital signs. Fluid resuscitation is a dynamic process and requires continuous attention to detail.

BP, blood pressure; TBSA, total body surface area.

This formula calls for isotonic crystalloid fluid (lactated Ringer's solution) to be given at an initial rate determined from burn size and body weight. Because even experts disagree on the optimal quantity of fluid to be used, the formula provides a range of choices (from 2 to 4 mL of lactated Ringer's solution per kilogram body weight for every percent TBSA that is burned). Edema formation occurs throughout the first 24 hours post burn, but is most pronounced during the first 8 hours, so half the total fluid is given during that period. However, because inhalation injury, multiple trauma, and other factors can influence an individual's fluid requirements, regimens like the Consensus formula really only tell you where to *begin* resuscitation. Fluid administration should thereafter be guided by frequent and repeated evaluation of the patient. The maintenance of adequate urine output ($\geq 30 \text{ mL/hour}$ in adults; 1 to 1.5 mL/kg/hour in children) is used as an indicator of appropriate fluid intake and an important goal of treatment. The infusion rate is adjusted according to urine output and gradually decreased until a maintenance rate is reached. Vital signs, hematocrit, and other laboratory tests should be carefully monitored as well.

Fluid resuscitation does not stop fluid leakage into the interstitium; it is intended only to keep up with ongoing losses, which decrease over time. As resuscitation proceeds, therefore, so does tissue swelling. Fluid accumulating beneath the constricted eschar of a deep burn increases tissue hydrostatic pressure, sometimes to the point that circulation is compromised. Frequent evaluation of extremity pulses, sensory and motor function, and pain is essential to diagnose the progressive ischemia of a compartment syndrome. The treatment of compromised circulation in a circumferential burn is escharotomy. An escharotomy is an incision made through the rigid, leathery eschar to relieve the compression produced by ongoing edema, and thus, restore distal circulation. Figure 10-8 illustrates an escharotomy of the upper extremity. Compression by edema can also affect the chest and abdomen, resulting in respiratory compromise. Escharotomies can be performed on the torso and should provide immediate relief. Because escharotomies are always made through

burn wounds, they are repaired during burn wound excision and skin grafting, and usually leave no additional scars.



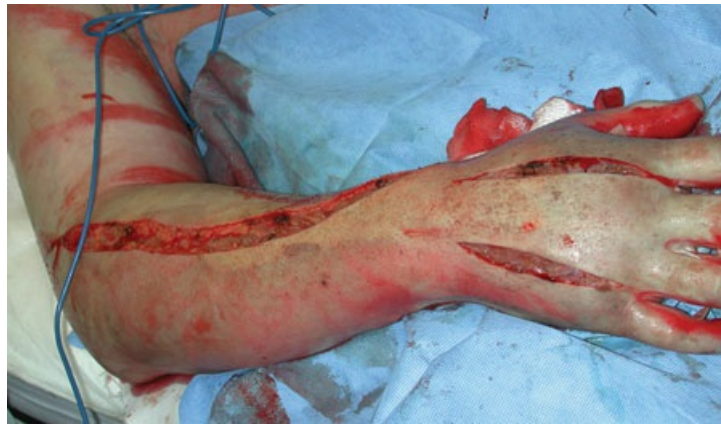

Figure 10-8 Escharotomy of the upper extremity. This extensively burned arm and hand developed progressive tense edema, numbness and tingling, and deep throbbing pain. Intramuscular pressures were measured using a sterile needle connected to a pressure transducer and were in excess of 30 cm H₂O. Escharotomies were performed at the bedside using deep sedation and electrocautery. The wound edges have separated markedly because of the underlying edema. It should be remembered that escharotomy does not reduce the *swelling* associated with the burn injury, but it is done to relieve the *compression* produced by edema accumulation beneath the unyielding surface of a deep burn injury.

However, escharotomies do not always provide adequate relief of edema-related pressure. When burns of the extremity are particularly deep, incisions through the underlying muscle fascia (“fasciotomies”) may be required to produce adequate decompression. This is more commonly required for high-voltage electrical injuries (Figure 10-9). In addition, massive fluid accumulation within the tissues of the abdomen can produce an abdominal compartment syndrome and require laparotomy to relieve this compression.



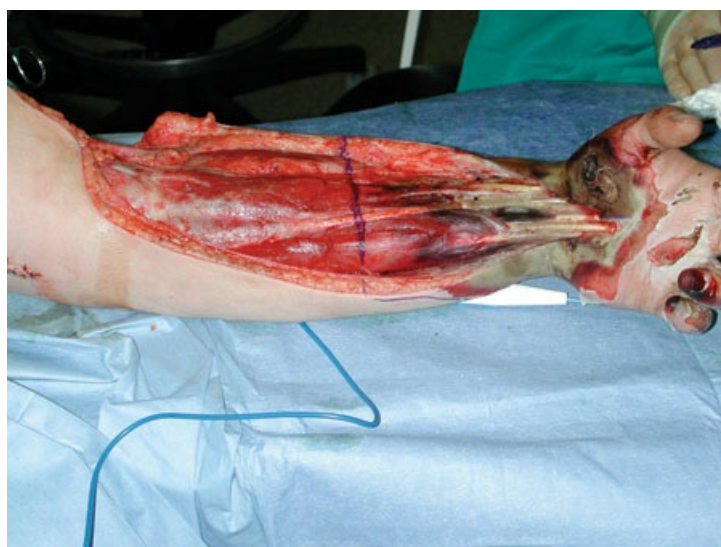

Figure 10-9 High-voltage electrical injury of the hand. Charring and full-thickness injury of the base of the palm is apparent. The fingers and wrist are “fixed” in flexion because of coagulation necrosis of the flexor

muscles of the forearm. Brownish necrosis of the flexor tendons and distal muscles are apparent. Note the dramatic separation of the skin edges following fasciotomy. The hand is unsalvageable; the blue line indicates the approximate level of amputation to be performed.

RESPIRATORY SUPPORT

Resuscitation of the patient with moderate to severe inhalation injury usually requires modifications. An inhalation injury is essentially a burn to the inside of the lungs, and the Consensus formula must be adjusted appropriately. The amount of fluid given should still be adjusted according to patient response, but it is common for the patient with inhalation injury to have higher intravenous fluid requirements from unseen fluid loss caused by lung injury. Ventilatory support and close monitoring of systemic arterial pressure, lactic acid, and urine output must be used to help titrate the amount of fluids the patient is receiving. The development of acute respiratory distress syndrome (ARDS) is very common with a severe inhalation injury. Overresuscitation with intravenous fluids can worsen the ARDS and should be avoided if at all possible. ARDS is diagnosed by a “ground-glass” appearance on chest radiograph coupled with the clinical syndrome of worsening respiratory failure. Aggressive modes of ventilator support are necessary to combat hypoxemia in patients with ARDS. Conventional ventilator settings must have adequate PEEP and low tidal volumes to minimize barotrauma. Newer ventilator modes, such as airway pressure release ventilation and pressure regulated volume control, may be useful in ARDS, as they reduce barotrauma. The treatment team must remain vigilant with respiratory care and patient positioning to reduce the risk of pneumonia from inhalation injuries. ARDS secondary to inhalation injury can progress to chronic respiratory failure; these patients may require tracheostomy and long-term ventilator support.

Wound Coverage Period

This phase of treatment begins immediately following fluid resuscitation and lasts for days to weeks until the burn wound either heals primarily or is successfully replaced with skin grafts. This period comprises most of the patient’s hospital care and is the period of most intensive treatment. Patients who attain successful wound closure usually survive, although they may face prolonged rehabilitation following this period of care.

EXCISION AND SKIN GRAFTING

Deeply burned skin is a great liability to the patient. Not only does burn eschar serve as a site for infection, but the loss of skin integrity causes increased evaporative fluid losses, severe pain, and an intense inflammatory response that can escalate, leading to multiple organ failure and death. If followed conservatively, deep eschar will eventually separate spontaneously, but this can take weeks or months, during which the patient is exposed to ongoing stress and the risk of infection. For these reasons, most burn centers now employ early excision, in which burned skin is cut off the underlying tissue. Two techniques are used: fascial and tangential excision. In fascial excision, the scalpel or cautery is used to excise the entire skin and subcutaneous tissue, usually to the level of the underlying fascia. Although this procedure is easy to perform, relatively bloodless, and permits good skin graft “take,” it is disfiguring and leads to joint stiffness and poor mobility (Figure 10-10). For the past two decades, the technique of “layered” or tangential excision has gained popularity. In this technique,

sequential thin slices of skin are removed with a dermatome until viable tissue is encountered. This technique requires skill and produces significant bleeding. However, the cosmetic and functional results of grafting this type of wound are often superior to those of fascial excision. Tangential excision of deep partial-thickness burns permits salvaging intact dermal elements, which improves the results of skin grafting. Most surgeons wait until fluid resuscitation has been completed before beginning excisional therapy in order to permit the stabilization of cardiovascular function and intravascular volume, which can be further compromised by surgical blood loss. Limited burns of mixed or indeterminate depth can be followed for 10 to 14 days before the decision to proceed with surgery must be made.



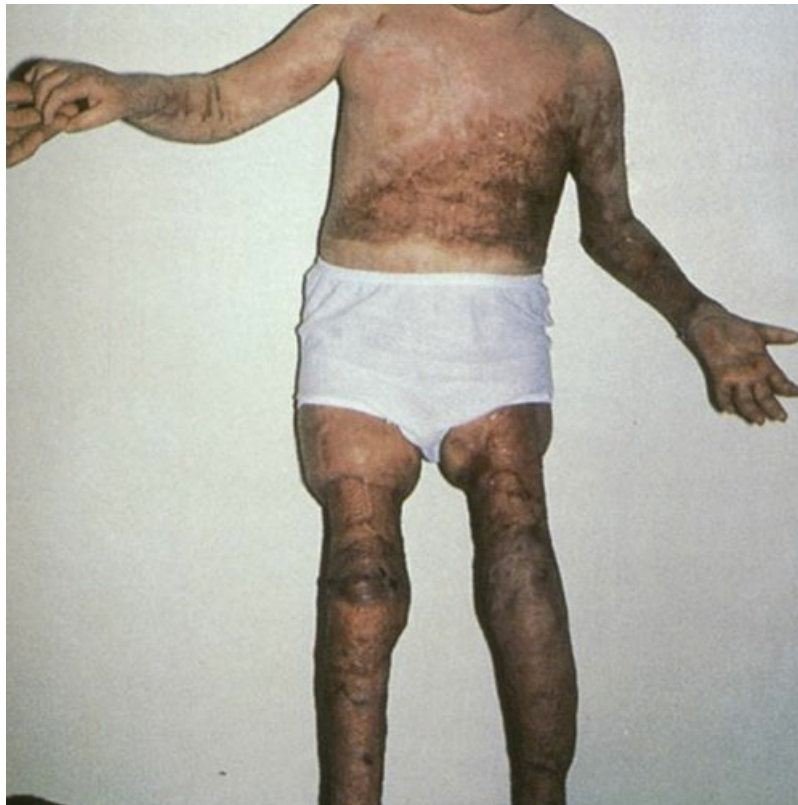

Figure 10-10 The long-term result of fascial excision and skin grafting. Fascia is well vascularized and will “take” skin grafts well. However, the resulting wound is stiff, and the lack of subcutaneous padding results in chronic discomfort and poor joint mobility, as well as the obvious problems with appearance.

Skin grafting is usually performed at the same time as excision. At present, permanent coverage of an excised wound can be achieved only with the patient’s own skin, called an autograft. Autografting can be performed using full-thickness or split-thickness skin grafts. Full-thickness grafts are obtained by excising an ellipse of skin from the groin or flank, which is closed with sutures. Split-thickness grafts are obtained by using a dermatome to harvest intact skin at the level of the superficial dermis, typically 0.004 to 0.015 inches in depth. This yields a graft with sufficient dermis for secure coverage of the excised burn, while leaving a wound superficial enough to heal spontaneously in 7 to 14 days. In treating very large burns, the urgency to remove eschar often requires that excision be performed even if no donor sites are available for grafting. Although the best functional and cosmetic results are obtained when sheet grafts are placed, when insufficient autograft is available, several techniques can be used to obtain wound coverage. First, skin can be expanded by

meshing or cutting multiple small slits in the skin. Many skin grafts are meshed to facilitate application and graft “take.” These grafts leave a permanent mesh pattern in the skin but produce durable coverage. Widely meshed autografts will cover larger areas, although the interstices of the mesh are prone to desiccation. The most widely used skin substitute is cadaver allograft, skin obtained from tissue banks. Other skin substitutes include freeze-dried pigskin, human amniotic membrane, and various synthetic materials. In recent years, considerable research has been devoted to the development of a man-made “artificial dermis,” which could be taken off the shelf and used to cover large burn wounds. Some of these products are used routinely, particularly in reconstructive surgery, but they still require coverage with thin autografts. Finally, it is possible to grow a patient’s own epidermal cells in culture. These cultured epidermal allografts are expensive, fragile, and easily lost because of infection. Nonetheless, they have proved lifesaving in some patients with massive burns.

INFECTION CONTROL

Although the skin surface after burning is virtually sterile for 24 to 48 hours, it is gradually repopulated with bacteria. Burn eschar—especially the thick, avascular eschar of deep burns—is an ideal culture medium for bacteria, which will rapidly multiply on such a surface. These bacteria may colonize burn eschar harmlessly, or, by penetrating through the burn wound, invade intact tissues and overwhelm local defenses, producing invasive infection, termed burn wound sepsis. Infection is also exacerbated by the immunosuppression that accompanies severe burn injury. Burn wound sepsis is often fatal and, until recently, has been the most common cause of death in hospitalized burn victims. With modern methods of wound management, however, it is now an infrequent occurrence in burn centers.

Much of the increased survival from burns achieved in the past 50 years is due to improved understanding and the treatment of burn wound infections. Beginning in the 1940s, systemic antibiotics like penicillin, as well as some topical agents, were used to control microbial contamination of burn wounds. The first widely used topical antimicrobial, silver nitrate solution, proved particularly effective in controlling infections caused by *Staphylococcus* and *Streptococcus* species. A variety of gram-negative infections then began to predominate as causes of burn wound infection. The development in the 1960s of two powerful topical agents, mafenide acetate (Sulfamylon) and silver sulfadiazine, helped control many gram-negative bacteria, which were then replaced by resistant *Pseudomonas* as a leading cause of infection. More recently, a host of powerful systemic antibiotics, and numerous other topical agents, have helped control *Pseudomonas* infections. This success has been followed by—and to some extent, caused—the emergence of multiply resistant bacteria (such as methicillin-resistant *Staphylococcus aureus*, *Acinetobacter*, and vancomycin-resistant *Enterococcus*), as well as fungi and other exotic organisms, as important clinical pathogens in burn victims. This problem is magnified by the development in many burn centers of entrenched, endemic microbial populations, which have proven very difficult to eradicate. Thus, because the medical community has developed evermore powerful antimicrobials for burn care, we have seen the microbial fauna adapt and continue to present new and unforeseen problems.

The most effective technique in the battle against burn wound infection is early burn excision and skin grafting, discussed previously. Meticulous wound care is an essential part of burn treatment during the repair

phase. Beginning immediately post burn, wounds must be washed regularly and carefully debrided of old topical creams and ointments, dried serum, and bits of loose eschar. Topical antimicrobials are effective only for a few hours, and most experts agree that their replacement, as well as regular and thorough debridement, should be performed at least twice daily. There are some new products that adhere to wounds and release antibiotics (usually silver) slowly; their use should be supervised by an experienced clinician because infection developing beneath these products can be particularly difficult to diagnose and treat. This is also true for freshly grafted burn wounds and skin graft donor sites.

As the prevention and treatment of burn wound infection has become more successful, other problems have gained prominence as causes of morbidity and mortality in burn victims. Pneumonia has emerged as the most common, and often the most troublesome, infection seen in burn patients. The bronchiectasis and mucous plugging that accompany inhalation injury create an environment rife for the development of infections and render them difficult to clear. Pneumonia, in turn, often serves as a stimulus for systemic inflammation and infection, leading to the development of multiple organ failure. Other infectious complications can occur in burn victims as well, including wound, urinary tract, and bloodstream infections. Septic thrombophlebitis can even occur in veins cannulated for vascular access.

NUTRITIONAL SUPPORT

As part of the hormonal response to burn trauma, metabolic rate rises dramatically and can exceed twice normal for prolonged periods, with a corresponding increase in nitrogen excretion. The massive catabolism post burn can result in a fatal degree of inanition within a few weeks if left untreated. Protein malnutrition causes both wasting of respiratory muscles and immune compromise, with resulting pulmonary infection and death. For this reason, burn patients require aggressive nutritional support and close nutritional monitoring throughout the wound closure phase of treatment. Enteral feeding is clearly superior to intravenous nutrition in burn victims; patients with large injuries should have the placement of enteral feeding tubes as soon as possible and the infusion of a high-protein liquid diet until they can demonstrate adequate oral intake. A variety of formulas have been used to predict the caloric requirements of burn patients. None is entirely satisfactory, due in large part to the wide variation seen among individuals and the fluctuations in energy expenditure that occur during the postburn course. Many experts recommend the routine measurement of energy expenditure using indirect calorimetry and of protein utilization by determining nitrogen balance at least weekly. The technique of indirect calorimetry calculates the energy requirements of an individual by measuring the oxygen consumed during normal breathing. The provision of a basic high-protein diet (1.5 to 2.0 g protein/kg body weight daily), in quantities sufficient to satisfy caloric requirements, remains the most important principle in the nutritional management of such patients.

The Rehabilitation Phase

Once burns are closed, major emphasis is shifted to rehabilitation. Providers should remember the adage that *rehabilitation begins at the time of injury*; do NOT wait for wound closure. As burn wounds heal, they contract because of the presence of myofibroblasts that begin to accumulate within wounds shortly after injury and continue to proliferate within the scar. If unopposed, burn scar contractures can immobilize extremities

completely and produce significant disfigurement. Much of the therapy provided during burn rehabilitation is aimed at preventing and correcting contractures. This therapy is more effective if begun soon after injury, while the scar tissue is still pliable, and before it can “set” into significant contractures. The scar tissue remains inflamed and continues to remodel and reshape itself for at least a year following injury. Burn patients are usually followed for at least that long. In addition to motion and stretching exercises, tight-fitting garments are frequently used to retard the growth of hypertrophic scars. These custom-made garments are worn until the scar tissue softens and erythema fades. Figure 10-11 shows a custom-made clear facemask used for the same purpose. The process of recovering completely from a major burn is long and labor-intensive, but the vast majority of burn victims can return to active and useful lives with appropriate therapy. The vast majority of patients return to work or school, even following burns of 70% TBSA or greater.



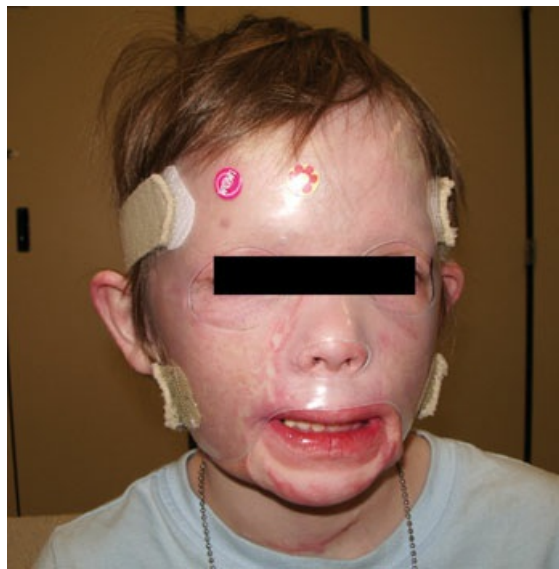

Figure 10-11 Compressive face mask. The child was burned in an automobile fire and required extensive skin grafting to her face. Long-term use of elastic face masks tends to produce deformities of the mandible in children; these masks are unattractive and socially stigmatizing. Instead, a rigid mask of clear plastic, which the patient wears for most of every day, was custom-made. This compresses the skin grafts as they remodel, resulting in a smoother result with fewer contractures. Such masks are typically worn for at least a year following injury.

Reconstructive surgery may be needed to correct particularly difficult contractures, resurface areas of unstable wound coverage, or improve cosmesis. This surgery is usually postponed until burn scars mature and soften. However, many reconstructive procedures can be avoided by early and continued application of physical therapy and other rehabilitative techniques.

SPECIAL PROBLEMS IN BURN CARE

Comprehensive care of burn patients often involves a number of issues that either are not regularly encountered in other surgical practices or present themselves in unique ways. These include the unique features of electrical and chemical injuries, the care of patients with minor burns, problems with pain control and itching, and the increasing trend for burn centers to treat other nonburn conditions. These are reviewed

here.

Chemical and Electrical Burns

Both chemical and electrical injuries can present unique problems in diagnosis and treatment. The degree of tissue damage produced by chemicals is determined by the nature of the agent, its concentration, and the duration of skin contact. Three classes of chemicals commonly produce skin injuries. Alkalis dissolve and combine with the proteins of the tissues to form alkaline proteinates, which contain hydroxide ions. These ions induce further chemical reactions, penetrating deeper into the tissue. Acids induce protein breakdown by hydrolysis, which results in an eschar that does not penetrate as deeply as the alkalis. These agents also induce thermal injury by heat generation with contact of the skin, further causing tissue damage. Organic compounds such as petroleum products, phenols, and others injure tissue by their fat-solvent action, which dissolves cell membranes. All three types of agents also pose the risk of systemic absorption and toxicity to both patients and providers.

A careful history should be obtained to identify the responsible chemical. Prompt treatment is imperative in minimizing tissue damage. Providers should wear protective gear and detoxify the patient completely before other care is delivered. All patient clothing should be removed, any dry powders should be brushed off the skin, and all chemicals should then be thoroughly irrigated with copious volumes of water. Hot chemicals such as tar can be left in place once cooled completely. If the chemical composition is known, monitoring of the pH of the irrigated solution will give a good indication of irrigation effectiveness and completion. The local poison control center may provide important information on specific chemical injuries, their severity, and possible adjunctive treatment, but initial detoxification—with appropriate protection of personnel—should always be instituted as quickly as possible.

Patients may have metabolic disturbances from pH abnormalities or from specific chemical toxicities (such as organophosphates). An arterial blood gas, electrolytes, and hepatic enzymes should be obtained. If the patient's condition deteriorates—such as obvious progression of the wound and/or progressive metabolic deterioration—urgent surgery may be needed to remove the wound entirely. Resuscitation should be guided by BSA involved. The depth of injury can be difficult to determine with chemical injuries: some may be more superficial than they appear, particularly in the case of acids, whereas alkaline injuries may penetrate beyond that which is apparent on exam and will require more fluid for effective resuscitation volume. Once initial care and resuscitation are completed, chemical wounds are managed in the same way as other burn injuries are done.

Electrical injuries occur when current enters a part of the body, such as the hand, and proceeds through tissues with the lowest resistance, generally nerves, blood vessels, and muscles, to exit through ground. Electrical injuries are classified as low-voltage (<1,000 V) and high-voltage (>1,000 V) injuries. Low-voltage injury, which typically results from household (120 V) current, is generally limited to the area surrounding the injury. The skin has high resistance to electrical current, and many low-voltage injuries produce only small cutaneous burns. However, with high-voltage injuries, typically from industrial current contact, the skin involvement may be limited, but associated underlying soft tissue damage may be extensive. Current travels preferentially beneath the skin, because deeper tissues have less resistance; tissues having the highest resistance generate the most heat. Deep tissues appear to retain heat so that the tissues next to the bones, especially

between two bones, often sustain more severe injury than more superficial tissue does. In fact, the superficial muscle may appear uninjured while the deeper muscle near the bones may be damaged. Thus, the true extent of tissue damage with high-voltage injury may be impossible to determine on initial inspection. See Figure 10-9 for an example of a high-voltage electrical injury.

Electrical injuries can cause a variety of wounds. Current flow through tissues, as described earlier, can result in deep tissue damage. In addition, current passing from its source to ground can generate an electrical arc or “flash” injury. Flame injuries can also result from an ignition of clothing without actual current flow through the patient. Electrical injury may also be associated with falls and can produce blunt trauma from tetanic muscle contractions. Lightning injuries are a type of very high-voltage direct current injuries. The blast associated with lightning strikes can produce significant trauma, including ruptured eardrums. Late complications include the development of cataracts and peripheral neuropathy.

In assessing a victim of electrical injury, the first step is to be sure that no potential for continued electrical damage exists. Current sources must be disconnected before the patient can be approached. Electrical injury can result in dysrhythmia, and many patients die from electrically induced ventricular fibrillation or cardiac standstill, so immediate attention to resuscitation is essential. All victims of electric shock should have an electrocardiogram (ECG) obtained; victims of high-voltage injury (and low-voltage injuries associated with abnormal ECG findings) should be monitored on telemetry for at least 24 hours. Because of the potential for multiple trauma from falls and muscle tetany, patients should be immobilized and treated as multiple-trauma victims. Victims of high-voltage injury should be referred to a burn center and will require formal resuscitation. These injuries often result in muscle damage and rhabdomyolysis; if untreated, this will lead to compartment syndromes and renal failure. Pigmented urine with myoglobin will appear tea colored. Intravenous fluid should be given to maintain adequate urine output, which should be 100 mL/hour or greater until the urine is clear or myoglobinuria is resolved. The use of bicarbonate to alkalinize urine and mannitol as an osmotic diuresis to enhance renal clearance of myoglobin has not been proven in prospective studies. Therefore, the use of these adjunct treatments should be individualized according to practitioners’ experience.

When compartment syndrome is suspected or myoglobinuria does not improve with resuscitation, emergent fasciotomy or exploration of muscles and debridement of the necrotic muscle may be needed. Early amputation of an affected limb may be required in severe cases. Figure 10-9 illustrates such a case.

Care of Outpatient and Minor Burns

Although burn centers concentrate on the care of patients with major injuries, many burn wounds are small and can be managed on an outpatient basis. More than a half million emergency department visits annually are related to burns, and over 75% are limited injuries (less than 10% TBSA). Even such small burns, however, can be important injuries, with significant associated pain, potential for infection, and disability. The overarching goals of treatment are to relieve pain, prevent infection, and encourage optimal healing with the least amount of scar formation.

Burns that involve small areas of injury can often be treated in a primary care or emergency department setting. Any burn patient with the evidence of inhalation injury, circumferential burns, burns to the face, hands, or perineum, or significant comorbidities is best referred to a burn center. Minor burns in children or in the elderly are less than 5% TBSA. The size of burns is often overestimated, and the use of standardized

tools such as the Lund and Browder chart (see Figure 10-7) is helpful in deciding on the most appropriate location and method of treatment.

As with major burns, treatment begins with removal of the offending agent and cooling the injury. It has been shown that ice water or ice cubes increase necrosis in experimental burns but that tap water at 12°C to 25°C is effective at reducing damage and providing initial pain relief. However, cooling should be applied only for a short time, because complications such as frostbite and hypothermia can result from prolonged cooling. After patient assessment and calculation of the burn depth and size, a decision is made regarding treatment in the outpatient setting, hospital admission, or burn unit transfer. Criteria for referral of burn injuries to specialized centers for care are listed in Table 10-2.

Epidermal burns without blistering do not require topical care. The treatment of superficial partial-thickness injuries should begin by thoroughly washing the wound. Although controversy exists regarding the treatment of blisters, they can often be left intact. However, once they rupture, blisters should be debrided to facilitate cleansing of the wound. Once washed and debrided, burns can be covered with a variety of topical agents, including antibiotic creams (silver sulfadiazine, mafenide acetate) or ointments (neomycin sulfate, bacitracin). Commercial products containing aloe vera have also been used with success. Historically, silver nitrate and silver sulfadiazine have been used to inhibit bacterial growth in burns. Because these substances are inactivated in a burn wound environment, they require frequent reapplication. Although the evidence for the direct benefits of such topical care for minor burns is lacking, it is unquestionably true that dressing these wounds relieves discomfort and provides psychological benefit to the patient. Encouraging frequent washing and reapplying topical compounds may provide their most important benefit. More recently, a variety of other silver-containing dressings (silver imbedded in hydrofibers or on polyethylene mesh, and nanocrystalline silver) have been developed for burn care. These dressings can be left on wounds for longer periods, lengthening the time between dressing changes, which reduces pain and the incidence of infection compared with traditional silver preparations. They are also cost-effective, considering the need for fewer dressing changes.

Oral antibiotics are not required for uninfected burns. Topical antibiotics and absorptive dressings are useful for most contaminated burns. Burns should be inspected daily to assess for infection and changes that become evident rapidly when infection occurs.

Deep partial-thickness burns or third-degree burns are covered initially with an antibiotic ointment and dressed. Depending on local expertise and size of the burn, they should be considered for local excision and grafting. Because these wounds heal by contraction and generate considerable scar formation, all but the smallest burns should be excised. The depth of the burn may be difficult to determine initially, so frequent examination is required. Burns can deepen during the first few days because of infection or desiccation. As described previously, small burns should heal within a few weeks; burns taking longer than 3 weeks will likely form hypertrophic scars and provide an unstable epithelium. For this reason, early excision is optimal.

Treatment of Itching and Pain

Morbidity from burns extends beyond the acute phase of treatment. The pain and anxiety associated with burn injury is a significant problem. Control of pain is essential to quality patient care. Pain should be assessed whenever other vital signs are taken and treated promptly and effectively. A variety of standard scales are

available to quantify pain by both patients and providers.

Analgesics are most effective for acute burn pain when given on a scheduled basis, before pain can escalate. The intravenous route is preferred during the resuscitation phase; intramuscular injections should be avoided because of highly unpredictable absorption and plasma levels and the pain of the injections themselves. Once resuscitation is completed, oral or enteral medications can be used to supplement injections as needed. The dose, route, and type of medication should be evaluated frequently to make sure pain is satisfactorily controlled.

The most commonly used analgesics for controlling acute burn pain are opioids. Morphine is most widely used. Fentanyl is shorter-acting and avoids oversedation following a procedure. Oral formulations of both agents are available in addition to intravenous preparations. In addition to opioid analgesics, anesthetic agents such as ketamine and nitrous oxide can be used to provide short-term relief of pain and anxiety during procedures. For outpatient treatment, combinations of hydrocodone or oxycodone with acetaminophen are often sufficient. Nonsteroidal anti-inflammatory drugs can be used for the relief of mild to moderate pain or as adjuncts to hydrocodone/oxycodone.

Anxiety is prevalent in burn patients and can exacerbate pain. Lorazepam, diazepam, and midazolam are the main anxiolytics used in the treatment of burn-related anxiety and are often used in combination with opiate analgesics; α_2 -adrenergic agonists such as clonidine and dexmedetomidine can also have excellent sedative, analgesic, and anxiolytic effects and have been used in burn patients with good results. Table 10-4 lists a number of medications commonly used for analgesia and sedation in burn centers. It should be noted that many of these agents should be used only in an inpatient, monitored setting.

TABLE 10-4 List of Analgesia and Sedatives Typically Used in Adult Burn Treatment

Agent	Recommended Dosages	Comment
Opiates		
Morphine sulfate	0.03–0.1 mg/kg IV	Morphine, fentanyl, and hydromorphone (Dilaudid) are the most widely used acute analgesics. All three agents can be used with patient-controlled analgesia devices for effective pain control. Oral preparations of these and other narcotics are preferred for long-term and outpatient use, but remember to use equi-analgesic doses when transitioning from intravenous to oral agents.
Fentanyl	50–100 µg IV, 0.5–1 µg/kg IV	
Hydromorphone	1–2 mg IV, 0.02 mg/kg IV	
Oxycodone	5–10 mg PO q 4–6 hr	These two widely used oral analgesics are less powerful than morphine and fentanyl but share the same risks of respiratory depression and dependency. They are often used in the rehabilitative phase of burn care and for outpatients. A long-acting form of oxycodone is available.
Hydrocodone	5–10 mg PO q 4–6 hr	
Benzodiazepines		
Midazolam	0.03–0.1 mg/kg IV	These are widely used benzodiazepines for sedation and relief of anxiety. They are not good analgesics, however, so other medications should be used to provide adequate pain control.
Lorazepam	1–4 mg IV, 0.04–0.08 mg/kg IV	
Diazepam	2–10 mg IV, 0.04–0.3 mg/kg IV	
Other Agents		
Propofol	0.5–1 mg/kg IV	Frequently used for short-term sedation for procedures and for sedation of mechanically ventilated patients. Airway support is required for use.

Ketamine	0.5–1 mg/kg IV	Can be given intramuscularly for short procedures in the outpatient setting. Associated with emergence problems, including delirium and nightmares. Can be used at a very low-dose continuous infusion (0.1 mg/kg/hr).
Dexmedetomidine	0.3–0.7 µg/kg/hr IV	Increasingly popular both for short-term sedation and for a more prolonged sedation of ventilated patients.
Clonidine	0.1–0.3 mg q 6–12 hr PO	Also available as a sustained-release patch. Should not be used as a single agent for pain control.

IV, intravenous; PO, by mouth.

Medications by themselves often do not control pain and anxiety completely. A variety of nonpharmacologic therapies have been tried to alleviate pain associated with burn injury, including cognitive techniques (breathing exercises, reinforcement of positive behavior, use of age-appropriate imagery, and behavioral rehearsal). Another approach to pain control is distraction. Distracting patients' attention using music therapy, movies, and games can help them better tolerate pain. Virtual reality systems can immerse patients' attention in a computer-generated world and engage them in multisensory interactions with that world, including touch, sight, and sound, providing profound relief of pain and anxiety. Studies have shown a significant reduction in pain in burn patients during dressing changes and rehabilitative therapies using virtual reality systems. Augmented virtual reality involves a virtual image being overlaid onto the physical world instead of immersion into an artificial virtual world to focus patient perception away from a noxious stimulus. Hypnosis can reduce pain and can be used as an effective nonpharmacologic approach to burn pain. Hypnosis uses a combination of relaxation, imagery, and cognitive-based approach.

In addition to pain, itching can be a severe, prolonged problem in burn patients. In a study from one outpatient burn clinic, 50% of the patients recalled moderate to severe pruritus. This often interfered with sleep and with the quality of life in general. At times, it causes wound breakdown because of scratching. Pruritus occurred in 32% of the cases with burns smaller than 2% TBSA, almost as frequent as pruritus in major burns. Although pruritus recedes with time, it can last for up to 12 years after the burn. Treatment is often not effective, with only 36% of patients in that study reporting benefit. Topical drugs (tricyclic histamine receptor blockers, doxepin) as well as gabapentin, dapsone, ondansetron, and H₁/H₂ blocker combination therapy have been employed. Simple cooling, transcutaneous electrical nerve stimulation, and massage have also been useful.

Burn Unit Treatment of Other Injuries

As burn units have evolved into centers for multidisciplinary expertise, they have often been used to treat other conditions that require critical care, specialized wound management, physical therapy, and rehabilitation. Among the conditions often referred to burn centers are the major exfoliative skin disorders and necrotizing soft tissue infections.

SKIN DISORDERS

Toxic epidermal necrolysis (TEN) and Stevens–Johnson syndrome (SJS) are rare, life-threatening exfoliative disorders involving the skin. They are caused by cell-mediated immune reactions resulting in the destruction

of basal epithelial cells by CD8-positive cells and macrophages in the superficial dermis. T cells then migrate into the epidermis, causing keratinocyte injury and epidermal necrolysis, analogous to the graft-versus-host disease that occurs in bone marrow transplant recipients. The disorders are distinguished primarily by the extent of cutaneous involvement: TEN is defined as >30% BSA desquamation, whereas SJS has less than 10% BSA involvement. Patients with 10% to 29% BSA involvement have an SJS/TEN “overlap.” Because TEN is the most severe form of this disorder, it is most frequently referred to burn centers for care.

Drug exposure causes 80% of all TEN cases. Dilantin and sulfonamide antibiotics are involved in 40% of all cases; however, other agents, such as nonsteroidal anti-inflammatory agents, other antibiotics, upper respiratory tract infections, and viral illness have also been implicated. High-risk groups include patients with seizure disorders, metastatic cancer (particularly brain metastases), urinary tract infections, allogenic bone marrow transplants, and HIV infections.

A viral-like prodromal phase consisting of fever and malaise is frequently reported shortly after exposure to the inciting agent. Following this, a macular rash develops that spreads, often becoming confluent. The syndrome may involve any mucosal surface, including the oropharynx, eyes, gastrointestinal tract, and tracheobronchial tree. Patients have evidence of epidermal necrosis with large areas of epidermal detachment on physical examination. Nikolsky sign, the separation of the epidermis with moderate digital pressure, is a common physical finding. This is illustrated in Figure 10-12.



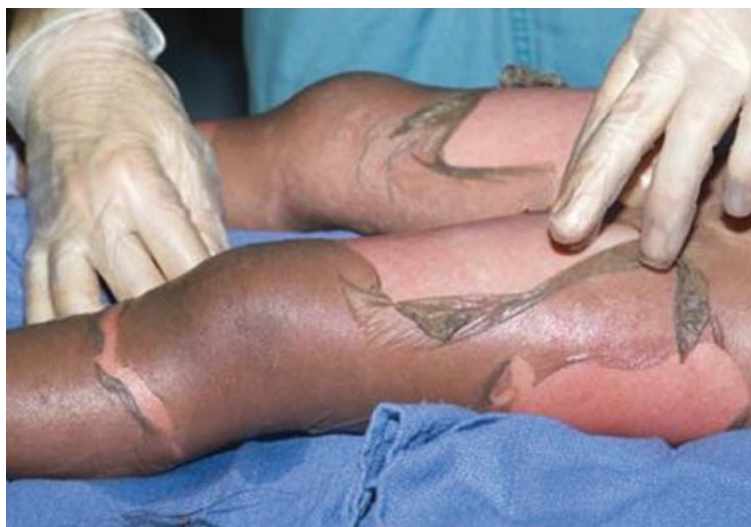

Figure 10-12 Severe toxic epidermal necrolysis. This child demonstrates confluent epidermal sloughing, which is readily removed with gentle pressure (Nikolsky sign).

TEN and SJS treatment begins with immediate discontinuation of the inciting agent. Skin biopsy at the edge of the blistered area and adjacent uninvolved skin should be performed to distinguish TEN/SJS from infectious (staphylococcal scalded skin syndrome, viral exanthem) or immunologic disorders. Once diagnosis is confirmed, wound management is a critical component of treatment, as secondary skin infections are the major cause of death. Because TEN involves separation of the dermal–epidermal junction, it is similar to a partial-thickness burn wound, which can heal without operative intervention, provided that appropriate supportive therapy is given. Debridement of devitalized tissue and the use of appropriate temporary wound coverage are vital. A wide range of regimens for temporary wound coverage have been proposed, including

xenograft, biosynthetic wound dressings, allograft, Xeroform gauze, 0.5% silver nitrate soaks, and antimicrobial wound dressings. Sulfa-containing topical agents are generally avoided because of their involvement in the etiology of TEN. To date, there are no clinical trials that prove the superiority of any given regimen. What does appear to make a difference is protocol-driven care by an experienced burn center. This includes fluid therapy, ventilator support when needed, aggressive nutrition, and physical therapy. Ocular involvement is frequent, and as many as half of the survivors have severe long-term sequelae. Ophthalmologic consultation should be obtained early in the course of the disease in order to diagnose and treat pseudomembranous or membranous conjunctivitis.

A number of systemic therapies for TEN and SJS have been proposed as well. Although systemic steroids reduce the inflammatory response, they have not improved survival in TEN or SJS after the development of desquamation. The use of immunoglobulin was recommended because of its inhibition of CD95 in an experimental model. However, clinical studies have not demonstrated the benefit of immunoglobulin administration.

Mortality from TEN ranges from 20% to 75%. A multicenter review of 199 patients treated in U.S. burn centers reported a mortality of 32%. Mortality risk from TEN has been associated with multiple factors, including age more than 40 years, the presence of malignancy, >10% TBSA of sloughed epidermis, elevations in blood urea nitrogen level and serum glucose, acidosis (serum bicarbonate < 20 mEq/L), and heart rate more than 120 beats/minute. Mortality is due primarily to sepsis, multisystem organ failure, and cardiopulmonary complications. Long-term sequelae include abnormal pigmentation, a loss of nail plates, phimosis in men, vaginal synechiae in women, dysphagia, conjunctival scarring, lacrimal duct damage with decreased tear production, ectropion, and symblepharon (adhesion of the eyelid to the eyeball). Close follow-up and referral to appropriate specialists is needed to optimize long-term outcomes.

SOFT TISSUE SURGICAL INFECTIONS

The term *necrotizing soft tissue infections* encompasses a variety of severe infections of the skin, subcutaneous tissue, and muscle that require immediate surgical excision. The continued use of other terms such as *necrotizing fasciitis*, *Fournier gangrene*, and *Meleney gangrene* has led to substantial confusion in the literature. Regardless of terminology, these infections share several characteristics: most are rapidly progressive, produce severe toxicity, and lead to a necrosis of involved tissues, which may spread rapidly. These infections are discussed in more detail in Chapter 8, but are mentioned here because their appropriate treatment often results in large wounds that burn centers are well equipped to treat. Like burn victims, such patients often require aggressive fluid resuscitation, meticulous wound care and surgery, critical care support, and prolonged rehabilitation.

SUGGESTED READINGS

- Cancio LC. Initial assessment and fluid resuscitation of burn patients. *Surg Clin North Am.* 2014;94(4):741–754.
- Deutsch CJ, Tan A, Smailes S, et al. The diagnosis and management of inhalation injury: an evidence based approach. *Burns.* 2018;44(5):1040–1051.

- Guilabert P, Usúa G, Martín N, et al. Fluid resuscitation management in patients with burns: update. *Br J Anaesth*. 2016;117(3):284–296.
- Rae L, Fidler P, Gibran N. The physiologic basis of burn shock and the need for aggressive fluid resuscitation. *Crit Care Clin*. 2016;32(4):491–505.

Sample Questions

Questions

Choose the best answer for each question:

1. A 63-year-old man with chronic obstructive pulmonary disease caught his home on fire while smoking in bed. He was trapped in the house for an unknown time period before firefighters extricated him. He presents to the emergency department with severe facial blistering, singed nasal hairs, black intraoral mucosa, a swollen tongue, and carbonaceous sputum. His pulse oximetry reads 85% on room air, and he is obtunded. What is the next best step in management?
 - A. Administer racemic epinephrine and steroids.
 - B. Draw an arterial blood gas for COHb levels.
 - C. Secure his airway by endotracheal intubation.
 - D. Place him on 10 L oxygen by humidified facemask.
 - E. Transfer him to the hyperbaric oxygen chamber.
2. A 25-year-old man suffers burns to 40% of his TBSA in an explosion at a natural gas drilling site. He requires emergent intubation and fluid resuscitation. During his first week of hospitalization, he undergoes a major operative procedure for excision and skin grafting. By the end of the third week in the hospital, his weight (which originally increased with resuscitation) has come back down, and he weighs 12 lb less than before the injury. What is the most likely cause for his weight loss?
 - A. Decreased nitrogen excretion and resulting catabolism
 - B. Increased nitrogen excretion and resulting catabolism
 - C. Protein malnutrition with respiratory muscle building
 - D. Immune system building with increased risk of pneumonia and bacteremia
 - E. Indirect calorimetry readings to support positive nitrogen balance
3. A 27-year-old man is sprayed with concentrated sulfuric acid while working in an oil refinery, sustaining burns to his face, hands, and forearms. He is brought immediately to the emergency room. On initial exam, he is awake and in pain. His clothes are soaked with acid. In addition to providing appropriate protection for all healthcare workers, the first step in management should be to:
 - A. debride his burns and complete a Lund and Browder chart.
 - B. immediately place the patient in a decontamination shower.
 - C. perform a secondary survey.

- D. begin fluid resuscitation.
 - E. contact the local burn center for referral.
4. A 6-year-old girl was burned in a house fire from which she was unable to escape. She was found unconscious by firefighters, who intubated her at the scene. On arrival in the burn center, she is found to have carbonaceous sputum, elevated COHb levels, and burns to 30% TBSA. You should inform her parents that inhalation injury significantly increases the mortality rate of patients with major burns *mostly* due to:
- A. increased metabolic rate and protein–calorie malnutrition.
 - B. persistent pulmonary infection and eventual development of multiple organ failure.
 - C. hypoxia.
 - D. airway obstruction.
 - E. increased fluid requirements for resuscitation.
5. A 19-year-old man is seen in the emergency department 20 minutes after a high-speed head-on collision with a tree, in which his car caught fire. He was not wearing a seat belt and was ejected from the vehicle. In the emergency department, he is alert, but he does not remember what happened. He admits to drinking a few beers earlier. His blood pressure is 75/40 mm Hg, and his heart rate is 140. His airway is patent. Breath sounds are equal bilaterally. Arterial blood gases reveal a PaO₂ of 140, a SaO₂ of 98%, a PaCO₂ of 34, and a pH of 7.33. He has burns to 15% TBSA, involving his anterior trunk and legs. His abdomen is covered with burns but appears distended; tenderness is hard to determine because of painful burn wounds. What is the most likely cause of his hypotension?
- A. Smoke inhalation injury
 - B. Burn shock
 - C. Intra-abdominal hemorrhage
 - D. Ethanol intoxication
 - E. Closed head injury

Answers and Explanations

1. Answer: C

This man presents with every manifestation of inhalation injury, which is the most frequent cause of death in victims of structural fires. Oxygen therapy is essential, but this man likely does not have an adequate airway. Securing his airway is the first principle of treatment. For more information on this topic, please see the section on Primary Survey.

2. Answer: B

In response to the increased metabolic demands of a major burn, skeletal muscle is broken down to provide an available energy substrate. This results in increased nitrogen excretion and a loss of lean body mass, which can exceed a half pound per day. Cardiac muscle and respiratory muscles are not immune

from these effects, and as muscle wasting continues, both heart failure and respiratory failure can occur. A loss of as little as 15% lean body mass can lead to a fatal degree of inanition within a few weeks of injury. For more information on this topic, please see the section on Nutritional Support.

3. Answer: B

The patient illustrates the danger that healthcare workers face when dealing with hazardous material spills. Unwary physicians and nurses who attempt to help this man could suffer serious burns from the acid on his clothing, which is continuing to burn the patient as well. This chemical must be neutralized before a primary survey can be conducted safely. All of the other answers are appropriate steps in treatment but should not be performed until after the patient is decontaminated. For more information on this topic, please see the section on Chemical and Electrical Burns.

4. Answer: B

Although inhalation injury can produce immediate death from CO poisoning and hypoxia, patients who survive the initial event should survive this problem. Similarly, airway obstruction is usually a treatable problem with a limited time course. Pneumonia is the most worrisome complication of smoke inhalation because it is often persistent/recurrent and difficult to treat. Persistent infection—including pneumonia—often leads to development of the multiple organ failure syndrome, which is usually fatal. For more information on this topic, please see the section on Pathophysiology of Inhalation Injury.

5. Answer: C

This patient illustrates the importance of the secondary survey in victims of burn injury. This man's burns are too limited in extent to cause severe shock, especially so soon after injury. Smoke inhalation is doubtful, especially with good blood gases. There is no evidence for ethanol intoxication or closed head injury. Unless a second injury (i.e., abdominal trauma) is *considered*, it will not be diagnosed. For more information on this topic, please see the section on Secondary Survey.

Abdominal Wall, Including Hernia

Tananchai A. Lucktong, Thomas L. Gillespie, Gaétan Brochu, and Rachel L. Slotcavage

A hernia of the abdominal wall is a clear, defined defect in the muscles and fascia through which abdominal contents can protrude. This can potentially cause trapping of the contents (incarceration), bowel obstruction, and ischemia (strangulation), depending on what structures are involved and how tightly they become entrapped. Hernias can occur in various regions of the abdominal wall (Figure 11-1). For the purposes of this discussion, hernias will be grouped into two primary categories: those of the main abdominal wall and those of the groin or myopectineal orifice (MPO). There is also an independent hernia type, the obturator hernia, which will be discussed separately.

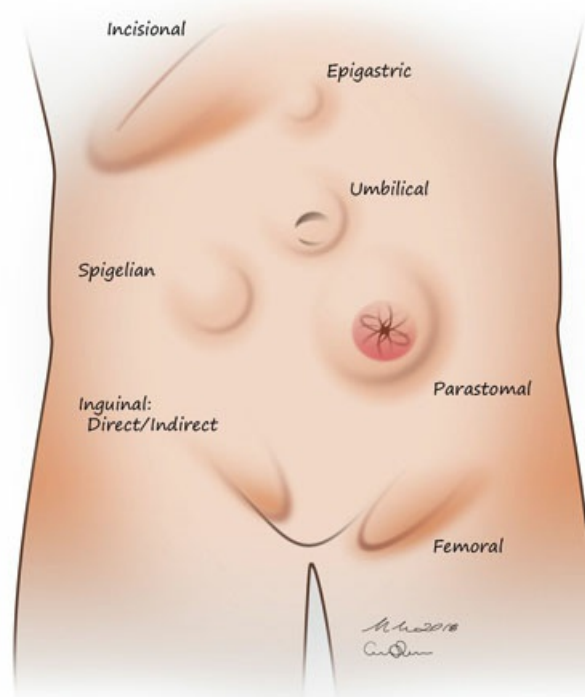

Figure 11-1 Possible sites of abdominal wall and groin hernias. Myopectineal orifice hernias include the inguinal and femoral hernias. (Illustrated by Charlotte R. Spear and Marco A. Marchionni.)

ABDOMINAL WALL HERNIAS

Anatomy

Abdominal Wall Layers

The anatomy of the abdominal wall can be divided into central and lateral areas, comprised of several layers each (Figure 11-2). The central abdominal wall consists of the linea alba, which is a fusion of the anterior and posterior rectus fascial layers at the midline. Lateral to this, the anterior and posterior rectus sheath encircle the rectus muscles superiorly. Unlike the anterior rectus sheath, which extends from xiphoid to pubis, the posterior rectus sheath extends only to just below the umbilicus, and terminates at a line known as the “linea semilunaris,” semilunar ligament, or arcuate line. Below this line, the central abdominal wall is composed of only the rectus muscle and anterior rectus sheath.

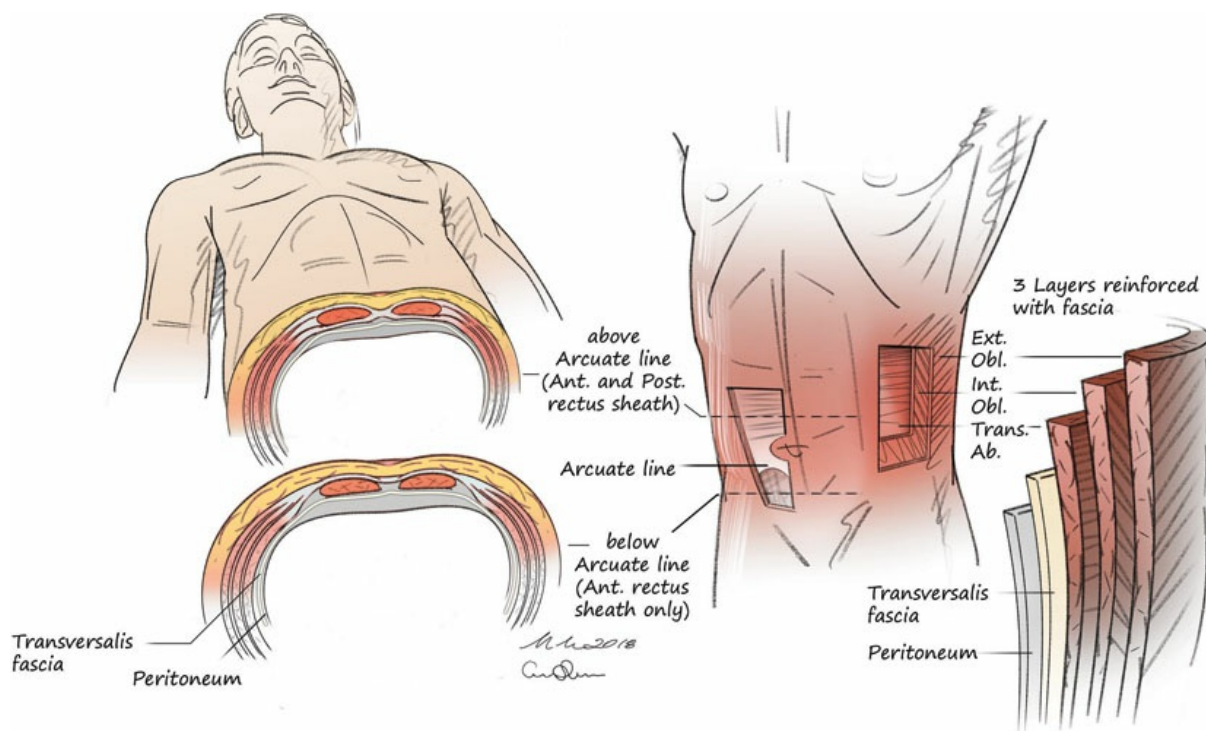

Figure 11-2 Layers of the main abdominal wall, including the changes above and below the arcuate line. Ant, anterior; ext, external; int, internal; obl, oblique; post, posterior; trans. ab, transversus abdominis. (Illustrated by Charlotte R. Spear and Marco A. Marchionni.)

The lateral abdominal wall is comprised of several layers with somewhat less prominent fascial layers. The external oblique muscle forms the most superficial layer, followed by the internal oblique muscle, then the transversus abdominis muscle. The transversalis fascia is the innermost layer, underlying the transversus abdominis muscle, and is closely associated with the peritoneum.

Blood Supply and Innervation

The blood supply to the central abdominal wall is derived from the superior and inferior epigastric vessels, which run in a craniocaudal direction within the body of the rectus muscle. Perforator vessels supplying the

overlying skin and subcutaneous tissue branch off the epigastric vessels and exit anteriorly along the length of the rectus abdominis. Blood supply and innervation for the lateral aspect of the abdominal wall comes primarily from segmental branches, which run from lateral to medial.

Main Hernia Types

Hernias of the main abdominal wall can be divided into several types. Ventral hernias are primary hernias with no associated prior incision and are located anywhere along the midline above or below the umbilicus. Umbilical hernias occur specifically within the umbilicus, usually producing a protrusion of the umbilical skin. Incisional hernias develop along prior surgical incisions and may be located anywhere on the abdominal wall. All hernias can present as initial first-time hernias or as recurrences of prior repairs.

Special Situations

Several special abdominal hernias exist outside of these broad categories; these are generally beyond the scope of this chapter. There are two exceptions worth mentioning. First, the Spigelian hernia occurs at the junction of the inferior edge of the posterior rectus sheath and the lateral border of the rectus abdominis, at the arcuate line (Figure 11-3). It has a characteristic location in the right or left lower quadrant, and usually involves only the posterior elements. Because it does not typically penetrate the anterior portion of the abdominal wall, it may not be a visible or palpable bulge on the surface.



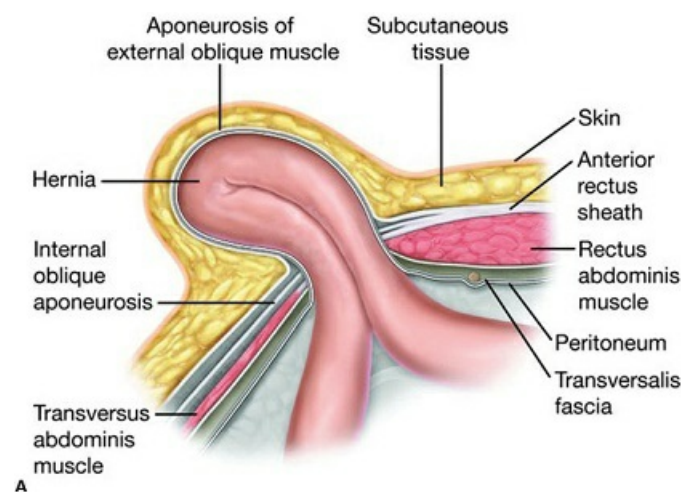

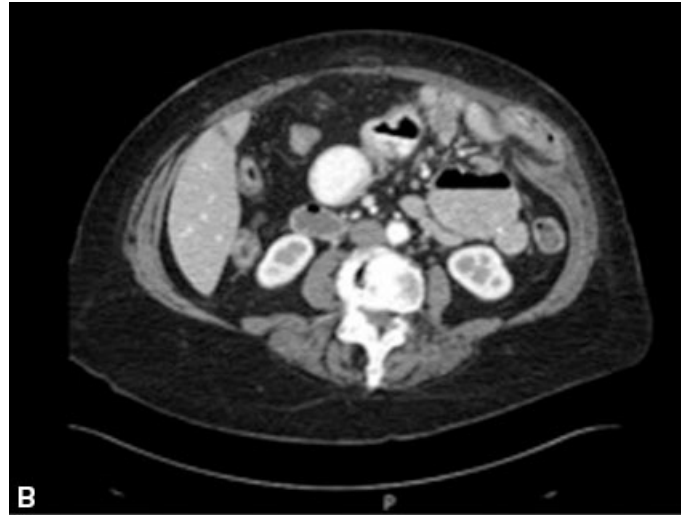

Figure 11-3 Spigelian hernia. A, Schematic axial view. B, Spigelian hernia as seen on computed tomography (axial view). Note that the external oblique remains intact overlying this hernia. (A, From Jones DB, Fischer JE. *Master Techniques in Surgery: Hernia*. Philadelphia, PA: Lippincott Williams & Wilkins, A Wolters Kluwer business; 2013.)

Secondly, parastomal hernias develop within the fascial opening of an ostomy, with herniation of additional viscera alongside the stoma. Parastomal hernias can affect stomal function. Many options are available to repair parastomal hernias, including the laparoscopic or open procedures discussed in the following paragraphs, as well as relocation of the stoma to an area of intact abdominal wall.

Finally, it is important to note that the term *hernia* implies at least a partial defect in the abdominal wall. On the contrary, rectus diastasis is a thinning of the upper midline abdominal wall without a defect. This is caused by stretching and attenuation of the linea alba, causing the rectus muscles to deviate laterally (Figure 11-4). Rectus diastasis often presents as a bulge on Valsalva, and can be confused with a ventral midline hernia. Because only attenuation is present without a true abdominal wall defect, rectus diastasis does not carry any risks of incarceration and strangulation and does not require intervention.

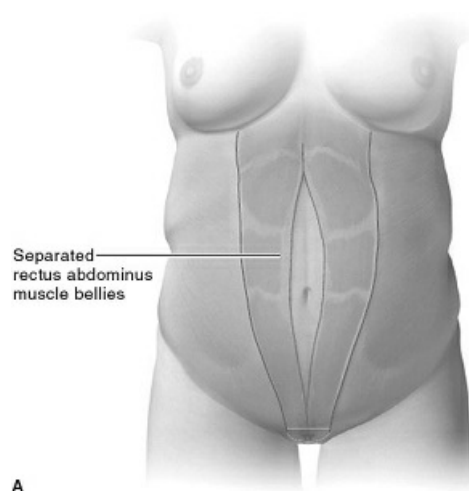

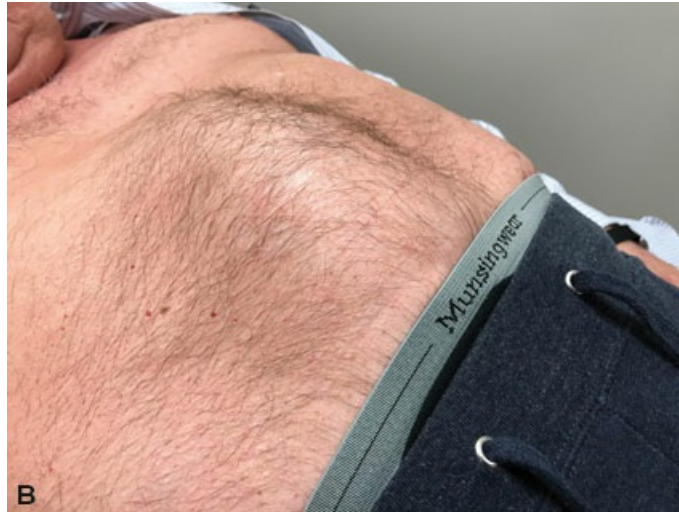

Figure 11-4 A, A schematic of rectus diastasis. B, A patient with rectus diastasis. Note the bulging of the upper midline abdomen when the patient does a “sit-up” maneuver. (A, Reprinted with permission from Irion JM, Irion GL. *Women’s Health in Physical Therapy*. 1st ed. Philadelphia, PA: Lippincott Williams & Wilkins. Copyright © 2010 Lippincott Williams & Wilkins, A Wolters Kluwer business.)

Clinical Considerations

The overall goal in hernia management is to minimize patient risk of incarceration or strangulation while maximizing potential for a good outcome. Clinical presentation, surgical history, hernia-specific factors, and patient factors all play significant roles.

Clinical Presentation

Hernias have four typical presentation patterns: asymptomatic, symptomatic, subacute, and acute. Asymptomatic hernias are typically found during evaluation by a health care provider but may be noticed by the patient. These hernias may not require repair, as discussed in the following paragraphs. Asymptomatic hernias are most often reducible, meaning the hernia contents can be returned to the true abdominal cavity. This may occur either spontaneously, such as when a patient lies in the supine position, or manually, where the patient or healthcare provider can push the contents back into the abdomen. Among reducible hernias, those with smaller fascial defects or those requiring difficult manual reduction may pose a greater risk of complications.

Symptomatic hernias may present in a variety of ways, both with subacute and acute symptoms. Reducible hernias may still be symptomatic. The most common subacute presentation is pain at the hernia site or abdominal cramping. This may occur continuously or intermittently, and is often exacerbated by heavy lifting or physical activity. Symptomatic hernias should be fixed if the risk–benefit analysis favors repair. However, one should be certain that it is the hernia that is causing pain, because the symptoms may not be due to the hernia, so hernia repair will not relieve discomfort.

Incarceration of a hernia is defined by “trapping” of the contents within the hernia, such that the intra-abdominal contents are no longer reducible. Incarceration by itself, especially without pain, is not necessarily an indication for emergent management. However, incarcerated hernias are one step closer to possible

strangulation, defined as ischemia of the hernia contents, and require more urgent attention than reducible hernias. Newly incarcerated hernias should be repaired within 4 to 6 hours of presentation to avoid complications. An attempt to reduce the hernia under sedation by an experienced provider is acceptable in a hemodynamically stable patient without lab abnormalities that indicate strangulation, such as leukocytosis or acidosis. After reduction, the patient must be observed in the hospital, because strangulated contents may have been reduced back into the abdominal cavity. The strangulated contents may infarct or may have already infarcted, necessitating exploratory abdominal surgery (e.g., laparotomy, celiotomy). Acutely incarcerated hernias that cannot be reduced often require urgent surgical repair. Chronically incarcerated hernias with no evidence of strangulation should have surgical repair as soon as is feasible, after assessment of the patient's comorbidities.

Patient presentation can provide critical information regarding the need for urgent or emergent hernia repair. Intractable nausea and vomiting, severe pain, tachycardia, fever, focal peritonitis, leukocytosis, acidosis, or obstruction on imaging all point to the need for emergent surgery because these symptoms can indicate the presence of strangulation. Strangulation is also identified by the presence of focal peritonitis, acidosis, leukocytosis, or change of color in the overlying skin, suggesting necrosis of underlying tissues. If the hernia contents are strangulated, emergent surgical intervention is required and attempt should be made to reduce the hernia. If there are infarcted organs in the hernia contents, they will also require resection.

Surgical History

Patient history can provide useful information regarding the nature of prior abdominal pathology and the likelihood of intra-abdominal adhesions. Both of these are factors that may affect the hernia repair. Prior abdominal incisions, prior fascial dehiscence, or postoperative abdominal wound infection all increase the risk for incisional hernia. A history of prior abdominal tubes or ostomies may create disruptions in the abdominal wall that will affect how hernia repair should be conducted. Old operative notes and discharge summaries can be very helpful in this regard.

Hernia-Specific Factors

Adequate characterization of the hernia defect and determination of the exact location are useful in operative planning. If hernia size and location cannot be established by physical exam alone, computed tomography (CT) is useful to confirm the defect location and size, in addition to providing information about visceral involvement, the surrounding abdominal wall, and the position of a stoma, previously placed mesh, or other implantable devices.

Patient Factors

Modifiable Risk Factors

The decision for hernia repair should focus on modifiable risk factors, such as functional status, smoking, obesity, and medical comorbidities. Several of these risk factors may be modifiable to reduce perioperative morbidity. Nutritional optimization for the undernourished patient is critical to ensure adequate wound healing, especially with the large incisions used for repair of hernias of the main abdominal wall. Weight management for the obesity reduces overall perioperative morbidity, wound issues, and the risk of hernia

recurrence after repair. Smoking cessation is helpful from both a pulmonary complication and wound healing standpoint, and diabetes is associated with perioperative morbidity and mortality, limits wound healing, and increases the risk of infection. Hemoglobin A1C should be normalized if possible to <7 prior to elective surgery. Perioperative venous thromboembolism prophylaxis may also need to be considered. Routine mechanical prophylaxis with compression devices is appropriate for most patients, but high-risk patients may benefit from chemoprophylaxis (anticoagulation) as well. Patients already on anticoagulation will require a plan to bridge anticoagulation.

Perioperative Planning

In addition to the reduction of modifiable risk factors, prehabilitation improves preoperative strength, mobility, and overall recovery for patients with poor functional status. Plans may need to be in place for alternative, nonnarcotic pain control options—lidocaine drip, regional blocks of the transversus abdominis plane (TAP), and spinal or epidural blocks—which may reduce respiratory depression and aid in improving postoperative pain control, ambulation, and early return of bowel function. Often, such interventions are incorporated into perioperative prehabilitation and enhanced recovery protocols.

Patient Counseling

Preoperative patient counseling typically includes information regarding potential for bowel obstruction or strangulation prior to repair. This is critical in understanding the risk of repair versus nonoperative management, especially in those at the higher risk for perioperative morbidity and mortality. Recurrence risk after repair should focus on individual patient factors such as prior abdominal surgery, obesity, age, smoking status, overall activity level, and hernia size. Specific risks of hernia repair should be reviewed, including the risks of seroma, mesh infection, nerve impingement, and bowel injury, all discussed in the following paragraphs. Available online risk assessment tools can be very useful for patient education, including the American College of Surgeons risk calculator.

Surgical Approaches

The technique chosen must minimize the risk of recurrence while also limiting the potential for morbidity. Options for repair of hernias of the abdominal wall include primary, mesh, and component separation repairs.

Primary Repair

Primary repair involves physical closure of the hernia defect with suture alone. This approach is reserved for hernias that are at low risk for recurrence: very small hernia defects and initial hernias in patients with minimal risk factors for recurrence, such as obesity and smoking. Primary repair of an abdominal wall hernia must be carefully considered, because mesh repairs have much lower recurrence rates.

Mesh Repair

Mesh repair involves placement of mesh to strengthen the repair and reduce tissue tension to minimize recurrence risk. Hernia mesh can be broadly divided into absorbable or nonabsorbable and synthetic or biologic materials. Most commonly, a nonabsorbable synthetic mesh is used to achieve permanent closure of hernia defects. After implantation, abdominal wall tissues grow into the mesh pores, incorporating it into the

abdominal wall to strengthen the repair.

Mesh is used mainly in hernias with a higher risk for recurrence, because the use of mesh is associated with risk as well. Mesh can cause local tissue reactions, which can lead to scar, seroma formation, and erosion of the mesh into surrounding tissue. Erosion can be especially problematic when the mesh is located within the peritoneal space, in direct contact with visceral structures. Some meshes are intended for intraperitoneal implantation, manufactured with biochemical properties to mitigate this risk. As a foreign body, mesh is also susceptible to infection, which can be difficult to eradicate. Biologic mesh and absorbable meshes are less susceptible to infection than are the synthetic and nonabsorbable forms, because these meshes are incorporated into tissues or fully dissolve. Therefore, biologic materials and absorbable synthetics are used in situations of intra-abdominal contamination or uncontrolled diabetes, where the risk of mesh infection is high and/or only temporary closure is indicated. When the risk of mesh implantation is very high, primary repair may be used even for large defects, accepting the risk of recurrence while minimizing the risk of mesh-related problems.

Mesh can be implanted in a variety of ways (Figure 11-5). It can be placed as a reinforcing layer to support a primary closure, in either an onlay fashion, superficial to the abdominal wall musculature, or as an underlay, deep to muscle. Underlay mesh may be placed in the preperitoneal space, reducing the risk of erosion by using the peritoneum as a protective layer for the viscera, or intraperitoneal, commonly needed in situations where prior abdominal surgery has limited the ability to separate the peritoneum from the other layers of the abdominal wall. Mesh can also be placed as a bridge across a hernia defect when the native tissues cannot be brought together, in very large hernia defects. Mesh can also be placed between layers of the abdominal wall as part of a component separation repair, as discussed in the next section.

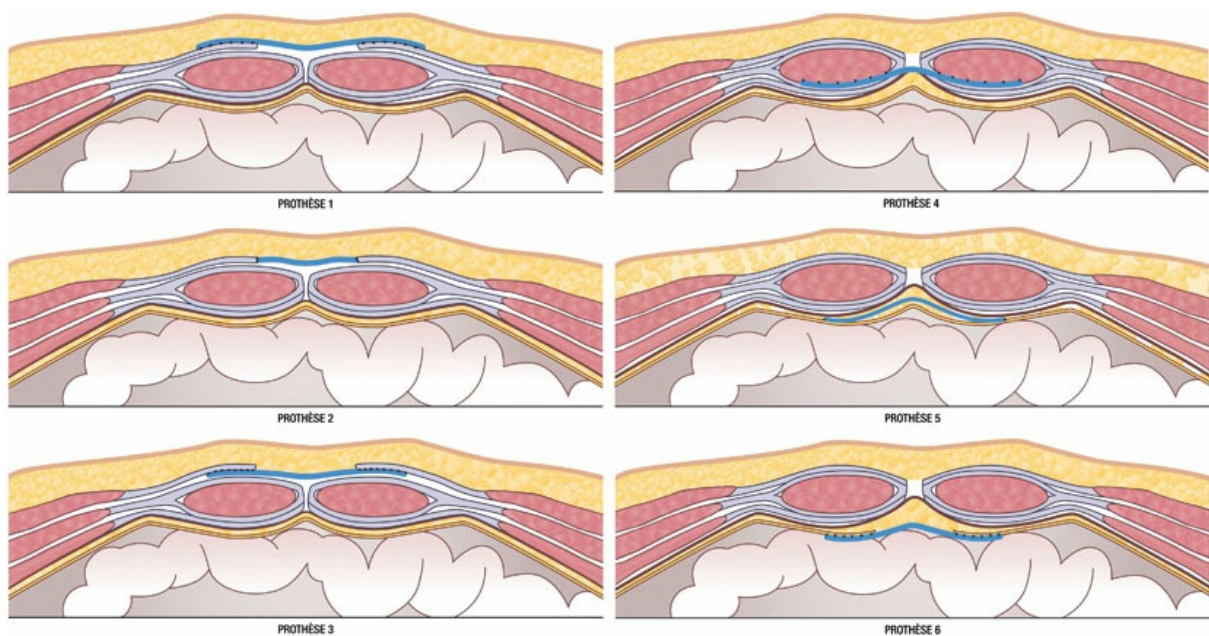

Figure 11-5 Positions in which mesh can be implanted during hernia repair. Note that sublay and retrorectus mesh fall under the section Component Separation Repair. (Illustration by Nancy Beauregard, CHU de Québec—Université Laval, Quebec, Canada.)

Components Separation Repair

This is a specific type of mesh repair that is generally reserved for larger, more complex midline abdominal wall hernias, including recurrent hernias. This type of hernia repair involves separation of the individual layers of the abdominal wall to gain length for tissue approximation to close the hernia defect. There are multiple techniques, most of which are beyond the scope of this chapter. For understanding, however, an example includes an anterior components separation that can be performed by dividing the external oblique aponeurosis laterally along the length of the abdominal wall (Figure 11-6). Because muscle fascia has a limited ability to stretch, incision of the aponeurosis allows the more flexible muscle to be pulled across a large hernia defect, approximating healthy tissue at the midline. Although these maneuvers can produce up to 10 to 12 cm of advancement toward the midline for defect closure, components separation can also be used to facilitate the placement of preperitoneal underlay mesh, as a barrier against erosion.

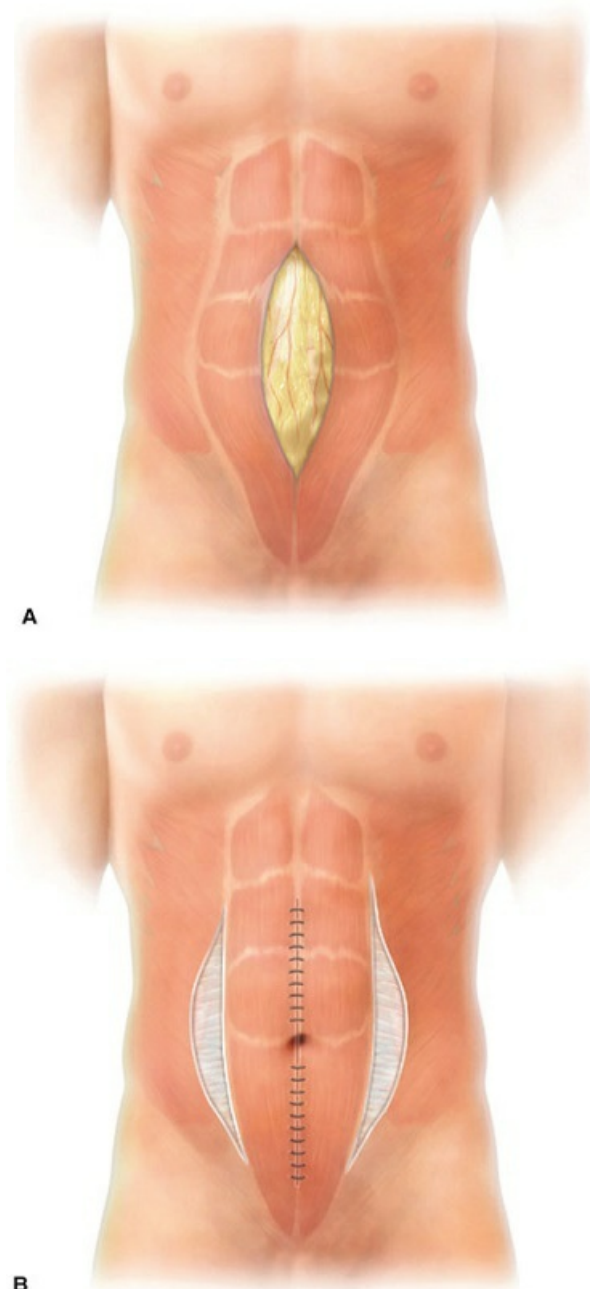

Figure 11-6 A, A midline ventral hernia. B, A postoperative view after hernia repair with anterior components separation. Note the relaxing incision of the external oblique aponeurosis laterally to the rectus muscles. The deeper abdominal wall layers are still present, keeping the abdominal wall intact. (Images from Wexner SD, Fleshman JW, Fischer JE. *Master Techniques in General Surgery Colon and Rectal Surgery Abdominal Operations*. Philadelphia, PA: Lippincott Williams & Wilkins; 2019. Copyright © 2019 Wolters Kluwer.)

Minimally Invasive versus Open Approach

Abdominal wall hernias can be repaired as described previously through an open incision or through a minimally invasive (laparoscopic or robotic) approach. The advantages to minimally invasive approaches are less potential incisional morbidity, shorter length of stay, and quicker recovery when compared with open approaches. The largest benefit of minimally invasive repair is significant reduction in surgical infection; however, these procedures can be more difficult because of the lack of tactile feedback and more restricted motion when compared with open surgery. Additionally, minimally invasive approaches may require further lysis of adhesions remote from the actual hernia site, because laparoscopic and robotic ports are often placed at some distance from the hernia and the abdominal wall must be cleared to those areas. Patients who undergo these approaches must also be able to tolerate general anesthesia to allow for intraoperative paralysis.

As a result, the open approach generally has the advantage of potentially being more straightforward with a shorter operative time. The open approach may also avoid the need for paralysis, and therefore may not demand general anesthesia, as well as avoiding the need for distant adhesiolysis. Finally, an open approach makes more sense when concomitant skin removal or scar revision is required.

Common Postoperative Issues

Seroma

Seroma can develop in the space previously occupied by the hernia contents or in other potential spaces that may have been created during dissection (Figure 11-7). Often, the peritoneal hernia sac is excised to reduce the risk of seroma formation, but sac excision does not completely eliminate the risk of seroma, especially among large hernias. Seromas can often be palpated, and the bulging raises concerns for possible hernia recurrence. On exam, the seroma will not increase in size with Valsalva, whereas hernia recurrence would, and seromas typically are not painful. If physical exam is insufficient to confirm the diagnosis, ultrasound or CT can be used to clarify. In general, seromas will resorb over time and do not require any intervention. Drainage of an otherwise uncomplicated seroma is not recommended because it can lead to infection.

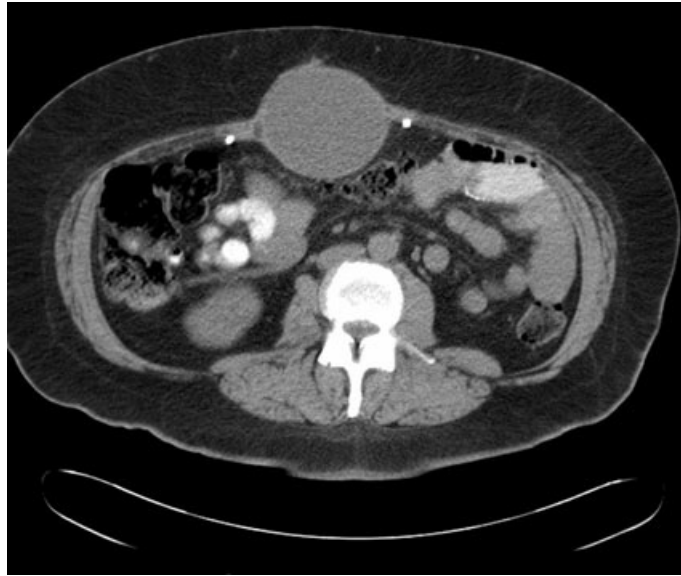

Figure 11-7 A postoperative seroma after incisional hernia repair as seen on computed tomography (axial view). Note the radiodensity on either side of the fluid collection representing tacks placed to fixate the edges of the mesh.

Infection

Surgical site infection is problematic in hernia repair because it can lead to poor fascial healing or mesh infection requiring explantation, both of which increase the risk of hernia recurrence. Prevention is critical through the use of preoperative antibiotics, avoidance of mesh implantation in contaminated fields, optimization of patient comorbidities, and using a minimally invasive approach when possible. Early recognition and management of superficial infection is critical in limiting the spread of infection from superficial tissues to the underlying mesh.

Neuropathic Symptoms

Periodically, patients undergoing abdominal wall hernia repair develop neuropathic symptoms related to intraoperative nerve damage, presenting as numbness, tingling, and hyperesthesia. Typically, minor issues are self-limited, although some patients require local injection, steroids, and medications for neuropathic symptoms. This is a more significant issue with hernias of the MPO.

Recurrence

All hernias have the potential to recur following repair. Prior abdominal surgery, obesity, age, smoking, patient level of activity, and the presence of chronic coughing or straining are factors that increase recurrence risk. Patients who have undergone hernia repair should be evaluated when new or recurrent symptoms arise to rule out the development of recurrent hernia. If physical exam is insufficient, further imaging with ultrasound or CT is appropriate.

MYOPECTINEAL ORIFICE (GROIN) HERNIAS

Anatomy

The groin hernia is notable for its extremely complex anatomy. All groin hernias are caused by a defect of the MPO of Fruchaud. The MPO is an area of inherent embryologic weakness in the pelvis caused by the egress of the testicle or round ligament and the iliac neurovascular bundle from the intra-abdominal compartment.

Myopectineal Orifice Boundaries

There are clear boundaries of the MPO. The inferior boundary is a ridge on the superior pubic ramus known as the “pectineal line or Cooper’s ligament.” The lateral boundary is the medial edge of the iliopsoas muscle. The superior boundary is made of muscle fibers from the transversus abdominis and internal oblique. These fibers curve to intersect the medial boundary, the rectus muscle. Of note, 3% to 6% of the time, the muscles of the superior arch continue parallel to the rectus as a tendon inserting upon the pubic tubercle itself, known as the “conjoint tendon.”

The MPO is not a plane but a cylinder (Figure 11-8). The irregular three-dimensional shape of the MPO changes when viewed from the anterior perspective (as seen in an open inguinal hernia repair) or the posterior perspective (as in a minimally invasive approach). Its shape is considered somewhere between an egg as seen anteriorly and a quadrilateral as seen posteriorly (note the egg shape on the left of Figure 11-8).

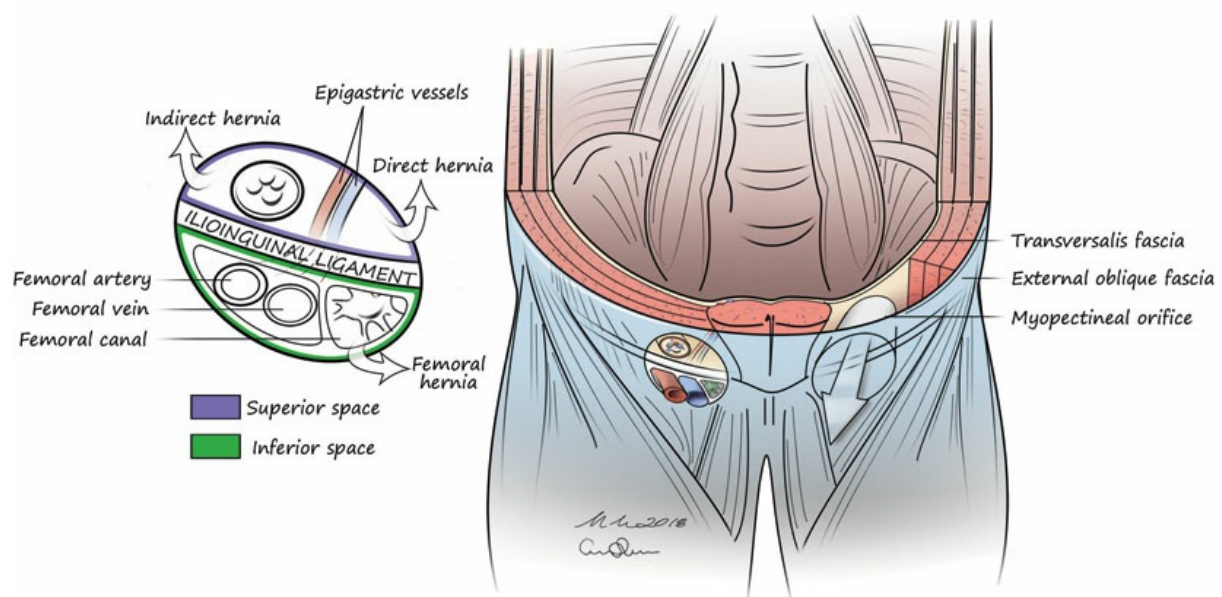

Figure 11-8 A schematic of the myopectineal orifice (MPO). Note the cylindrical shape that tunnels through the lower abdominal wall on the left groin. The right groin shows the anatomic structures passing through the space, with the relevant labels and locations of MPO hernias shown in the inset, **left**. (Illustrated by Charlotte R. Spear and Marco A. Marchionni.)

Myopectineal Orifice Spaces

There are three types of MPO hernias: femoral, indirect inguinal, and direct inguinal hernias, differentiated by the area of the MPO in which they occur (see Figure 11-8). The MPO is subdivided into two spaces by the ilioinguinal ligament (or Poupart’s ligament), which runs obliquely from the anterior superior iliac crest to the pubic tubercle. The area inferior to the ilioinguinal ligament is called the “femoral canal.” This inferior space of the MPO is where the femoral nerve, artery, vein, and lymphatics run. The “empty space” between

the nerve and lymphatics is known as the “femoral space” and is where femoral hernias occur. The MPO space superior to the ilioinguinal ligament is called the “inguinal canal” and is where the spermatic cord or round ligament exits the abdominal cavity. This is the space where the two primary types of MPO hernia, indirect and direct inguinal hernias, can be found.

Inguinal Canal Anatomy

Understanding the similarities and differences between direct and indirect inguinal hernias requires knowledge of the anatomy of the superior space of the MPO, known as the “inguinal canal.” Importantly, the MPO does not contain any muscular layers, in contrast to the main abdominal wall. The superior space of the MPO is covered only by the transversalis fascia posteriorly and the aponeurosis of the external oblique anteriorly, the transversus abdominis and internal oblique muscles having ended as the superior border of the MPO. Specifically, the superior MPO space is bounded by the diagonal line of the ilioinguinal ligament inferiorly and laterally, the rectus muscle medially, the transversalis fascia posteriorly, and the aponeurosis of the external oblique anteriorly. The entrance of the spermatic cord or round ligament to the inguinal canal is through a cephalad, posterior opening in the transversalis fascia. This is called the “internal inguinal ring,” and is covered anteriorly by the aponeurosis of the external oblique. The exit of the canal is a caudal anterior opening through the external oblique aponeurosis, called the “external ring,” which is covered posteriorly by the transversalis fascia. This angled penetration through the abdominal wall layers at two different points maximizes closure of the inguinal canal after descent of the testicle; the fact that the “descent” of the round ligament leaves no grossly visible structure is why inguinal hernia anatomy is commonly described using a male example, which will be continued here.

Embryologic Considerations

Understanding the path of descent of the testicle helps clarify the anatomy of the inguinal canal. First, the testicle exits the abdomen through the internal ring in the transversalis fascia and enters the inguinal canal. The testicle then travels medially through the narrow space between the transversalis fascia posteriorly and the external oblique aponeurosis anteriorly, moving within the abdominal wall. It then exits the canal through the external ring, the hole in the external oblique aponeurosis. As the testicle descends through the internal ring, the spermatic cord is wrapped by inferior fibers of the internal oblique, forming the cremasteric muscle, and it is temporarily enveloped by peritoneum. When the testicle arrives at its final position in the scrotum, the peritoneal connection known as the “vaginal process” should invaginate, eliminating direct connection with the peritoneal cavity. The envelope of residual peritoneum directly adherent to the testicle remains as the tunica vaginalis. If the connection between the tunica vaginalis and the intra-abdominal peritoneum fails to invaginate, the result is in a “pediatric hernia” in young children. If left uncorrected, the peritoneum in the scrotum will expand, fill with fluid, and become a hydrocele (Figure 11-9). This peritoneum also travels through the inguinal canal within the confines of the spermatic cord.

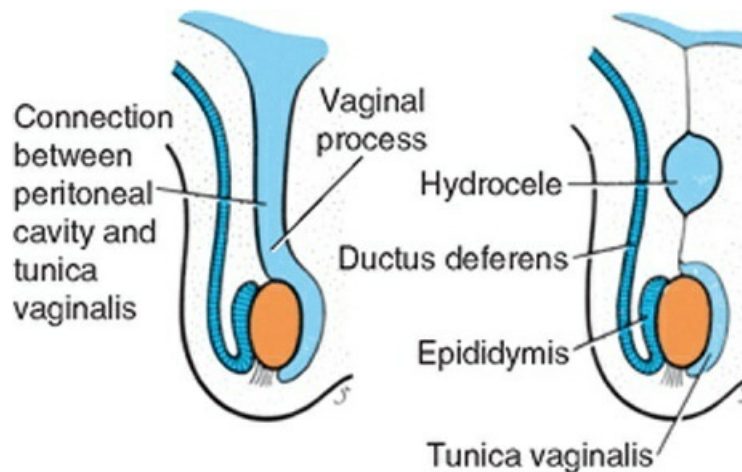

Figure 11-9 The process of hydrocele formation, when the vaginal process fails to fully invaginate. (From Sadler TW. *Langman's Medical Embryology*. 12th ed. Philadelphia, PA: Lippincott Williams & Wilkins; 2012. Copyright © 2012 Lippincott Williams & Wilkins, A Wolters Kluwer business.)

Inguinal Canal Spaces

Both direct and indirect hernias are caused by protrusion of abdominal contents into the inguinal canal through the transversalis fascia defect, or internal ring. The difference between the indirect and direct hernias is the exact location of the transversalis defect. Just as the MPO is divided into superior and inferior spaces (the inguinal and femoral canals) by the ilioinguinal ligament, the superior space (inguinal canal) is subdivided vertically into two spaces by the inferior epigastric artery and vein (see Figure 11-8).

An indirect inguinal hernia occurs when abdominal contents herniate lateral to the epigastric vessels. The sac of an indirect hernia will protrude through a weakened internal inguinal ring and will follow the spermatic cord within the abdominal wall. This is the same course taken by a pediatric hernia or hydrocele, and most hydroceles found later in life do have an associated indirect hernia and are congenital. A direct inguinal hernia occurs medial to the vasculature. The direct space is historically named Hesselbach's triangle, covering a large part of the floor of the inguinal canal. When there is a defect in Hesselbach's triangle, the hernia sac goes directly into the inguinal canal, and the distal aspect will abut the spermatic cord but does not travel through the internal ring along with it.

Myopectineal Orifice Hernia Types

We now have defined three spaces where hernias can occur within the MPO. The space below the ilioinguinal ligament, the inferior space of the MPO, is where femoral hernias occur. The two spaces above the ilioinguinal ligament are, laterally, the indirect, and medially, the direct, spaces of the superior MPO, which can each develop hernias of the same name. A patient may have a hernia in one, two, or all three of these spaces. A hernia in both the direct and indirect space is called a "pantaloon hernia"; there is a "leg" of peritoneum in both spaces, split by the fixed epigastric vessels.

Women rarely if ever have direct inguinal hernias. The most common of the three MPO hernias in women is the indirect hernia. It is important to note that women have a much higher incidence of femoral hernias than men, as a wider pelvis means a wider potential opening into the femoral space.

Special Situations

Other presentations of MPO hernias include a Richter's hernia, where only a portion of the circumference of the bowel is incarcerated or strangulated through the hernia defect. This is quite dangerous, because the patient will not have symptoms of bowel obstruction, because the bowel lumen is not involved, and strangulation can present with only pain. A sliding hernia occurs when the serosa of an organ is part of the hernia sac. This is more common in direct hernias because of the direct path into the inguinal canal. It is dangerous because opening the hernia sac into a sliding hernia could cause intestinal contents to spill into the hernia repair, preventing the use of mesh. A Littre's hernia occurs when a symptomatic Meckel's diverticulum is found in the hernia sac, and an Amyand's hernia contains the appendix.

Clinical Considerations

Patient Presentation

The best next step in the management of the patient depends on the severity of symptoms. It has been shown that an asymptomatic hernia or a minimally symptomatic MPO hernia rarely causes complications; therefore, watchful waiting is safe and surgery is not required, but most will require repair in the future. In contrast, asymptomatic femoral hernias should be repaired because they are more likely to incarcerate or strangulate.

Patients with symptomatic MPO hernias have a bulge in the groin. The bulge may enlarge with any increases in intra-abdominal pressure, such as lifting or coughing. MPO hernias are typically associated with discomfort, frank pain, burning, or a dull ache that is worse after a long day of standing. On physical exam, the bulge of a direct or indirect inguinal hernia will initiate above the ilioinguinal ligament but may extend all the way into the scrotum or labia majora. A femoral hernia will be felt entirely below the ilioinguinal ligament. If physical exam is not confirmatory, ultrasound may be helpful, but CT and MRI usually are of no benefit. The patient or healthcare provider should be able to at least partially reduce the bulge in a straightforward symptomatic hernia.

The issues of incarceration and strangulation apply to MPO hernias in much the same way as main abdominal wall hernias. Reduction of newly incarcerated hernias may be attempted in a hemodynamically stable patient without lab abnormalities, with postreduction monitoring. Clinical signs concerning for strangulation will warrant operative exploration, sometimes requiring a separate laparotomy incision if the extent of ischemia cannot be fully evaluated via a groin incision.

Surgical History

Operative strategy will be different if this is a first-time MPO hernia or a recurrence, and a history of prior abdominal surgery may signify the need for distant lysis of adhesions in a planned minimally invasive repair.

Hernia-Specific Factors

The primary assessment in an MPO hernia is whether the hernia bulge initiates above or below the inguinal ligament; this is, whether an inguinal or femoral hernia is present, but there is no physical exam finding or imaging study that will reliably differentiate indirect from direct inguinal hernias. Surgical techniques for repair of inguinal hernias are identical, whereas femoral hernias, lying in the inferior space of the MPO, require different repair techniques, because closure of a different MPO space is required.

Surgical Approaches

Surgical options for MPO hernias are based on surgeon preference, as well as the presentation of the patient. All surgical approaches adhere to the same overriding principles: hernia repairs should be performed in a tension-free manner, and mesh should not be used in contaminated wounds.

There are a variety of surgical approaches to hernias of the MPO, but these can be broadly divided into two categories: the anterior (open) approach and the posterior (minimally invasive) approach. Although these two approaches can be used for hernias of the main abdominal wall as well, the irregular shape of the MPO causes the anatomy to be quite dissimilar, depending on the surgeon's viewpoint.

Anterior Approach

The anterior, open approach for inguinal hernias requires an incision over the inguinal canal. The roof of the canal (aponeurosis of the external oblique) is opened, the hernia is reduced, and the direct and/or indirect defects in the floor of the inguinal canal are repaired. This can be done with or without mesh, but a mesh repair is standard for the MPO today.

Lichtenstein Mesh Repair

An anterior repair performed with mesh, which covers the anterior surface of the floor of the inguinal canal, is also known as a “Lichtenstein repair,” named for the surgeon who popularized the technique. In a typical Lichtenstein repair, mesh is affixed to the floor of the inguinal canal and covers both the direct and indirect spaces of the MPO, superior to the ilioinguinal ligament. The edges of the mesh are fitted to the boundaries of the superior space of the MPO (Figure 11-10). A keyhole is fashioned in the mesh superiorly to allow the spermatic cord to enter the inguinal canal, thus creating a new internal inguinal ring. The aponeurosis of the external oblique is closed over the mesh but left open inferiorly, creating a new external inguinal ring.

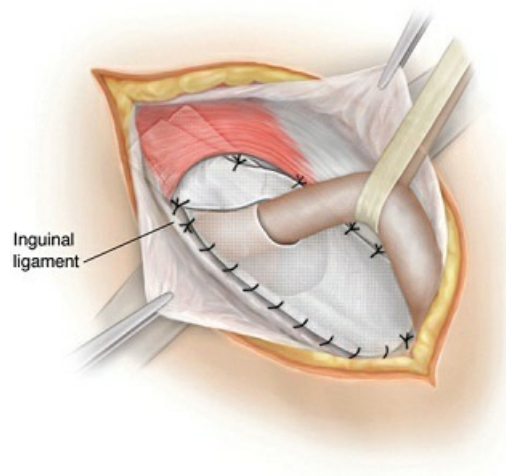

Figure 11-10 In a Lichtenstein repair, the mesh is used to bridge the aponeurotic arch superiorly and the inguinal ligament inferiorly. (From Hawn MT, Mulholland MW. *Operative Techniques in Foregut Surgery*. Philadelphia, PA: Wolters Kluwer Health; 2015. Copyright © 2015 Wolters Kluwer Health.)

Tissue Repairs

Although the use of mesh in the anterior approach is standard today, because the repair has less tension, a

lower recurrence rate, and less pain, it is important to understand the use of classical open approaches known as “tissue repairs.” These repairs are useful in situations of a contaminated field, because they eliminate the need for placement of mesh and help limit the risk of infection, and are, therefore, still used today, although rarely. Although technical details of tissue repairs are not asked on standardized tests, they are frequent topics of questioning by attending surgeons on the wards, especially regarding their use in femoral hernias. Tissue repairs are summarized in Table 11-1.

TABLE 11-1 Myopectineal Hernia Tissue Repairs

	Tissue Closed	Myopectineal Orifice Hernia Types	Notes
McVay	Conjoint tendon to Cooper’s ligament medially; conjoint tendon to ilioinguinal ligament laterally	Femoral Direct Indirect	Relaxing incision is needed to reduce tension^a
Bassini	Conjoint tendon to ilioinguinal ligament	Direct Indirect	- Relaxing incision is needed to reduce tension^a - Will NOT repair femoral hernia
Shouldice	Complex, multilayered repair	Direct Indirect	- Reportedly tension free - Will NOT repair femoral hernia - May have lowest recurrence rate of tissue repairs

^aSimilar to the process described for hernias of the main abdominal wall, under the section Components Separation Repair.

Posterior Approach

The posterior approach for inguinal and femoral hernias is usually performed either laparoscopically or robotically. The two primary minimally invasive techniques are the total extraperitoneal (TEP) approach and the transabdominal preperitoneal (TAPP) approach. Both posterior approaches use three small incisions and always use mesh. Interestingly, the posterior mesh approach is the only approach in which a single piece of mesh will cover all three spaces of the MPO (direct, indirect, and femoral). It is for this reason that femoral hernias should be repaired with a posterior approach.

The primary difference between the two posterior techniques is the placement of the camera and instruments relative to the peritoneum. The TEP procedure does not involve entering the true intraperitoneal abdomen. A space is made between the rectus muscle and the peritoneum through which the entire operation is performed. It can only be done using laparoscopic equipment. With the TAPP procedure, the abdomen is entered in the same fashion as any other minimally invasive procedure. The peritoneum is then stripped off the entire MPO, the mesh is placed, and then the peritoneum is reattached. This can be done laparoscopically as well as robotically. Both procedures sandwich a piece of mesh between the peritoneum and the MPO, and are equally useful for direct, indirect, and femoral hernias (Figure 11-11).

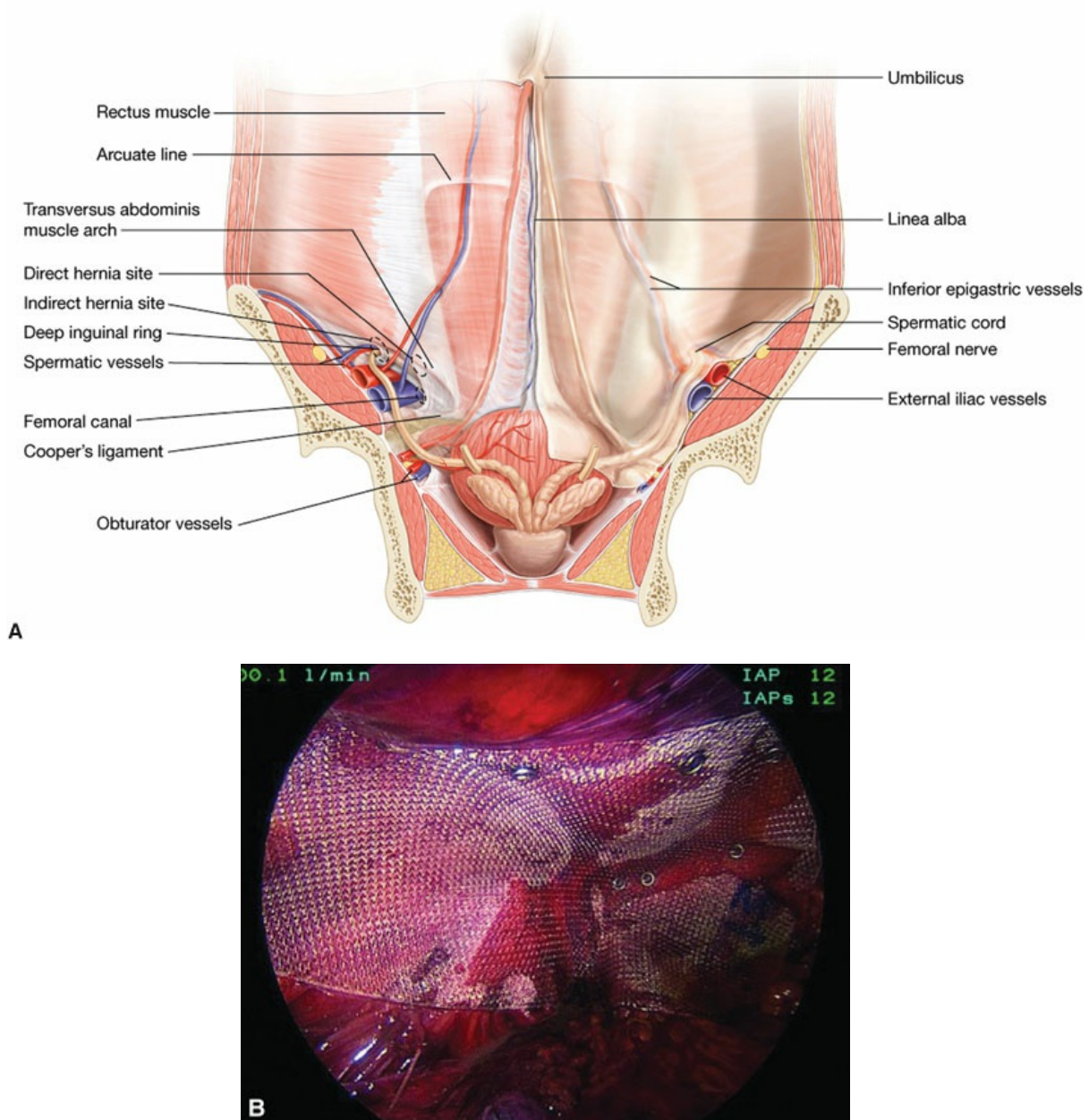

Figure 11-11 A, Anatomy of the inguinal canal, intraabdominal view. B, Laparoscopic repair using total extraperitoneal approach. The mesh covers the entire inguinal floor, including the posterior rectus sheath and its insertion on the pubis. (A, Reprinted with permission from Hawn MT, Mulholland MW, eds. *Operative Techniques in Foregut Surgery*. 1st ed. Philadelphia, PA: Wolters Kluwer Health; 2015; Figure 34-1. B, From Jones DB, Fischer JE. *Master Techniques in Surgery: Hernia*. Philadelphia, PA: Lippincott Williams & Wilkins. Copyright © 2013 By Lippincott Williams & Wilkins, A Wolters Kluwer business.)

Choosing a Technique

When choosing the optimal surgical approach to hernia repair, the surgical approach should be tailored to the specific needs of the patient.

First, as a rule, mesh repairs should be offered to all patients regardless of whether an open or minimally invasive approach is chosen. This is assuming a mesh repair is not contraindicated by contamination of the

surgical field, in cases of strangulated hernias with ischemia or necrosis, or inadvertent bowel injury.

Secondly, minimally invasive techniques have been shown to improve the speed of patient recovery because of less acute pain. Minimally invasive repairs are now strongly recommended for unilateral, first time, and femoral hernia repairs. Additionally, they are the preferred technique in women, because they can repair occult femoral hernias.

Surgical repair of MPO hernias has evolved. Large, open, mesh-free repairs such as the McVay and Bassini repairs have been supplanted with less morbid, open, mesh repairs such as the Lichtenstein repair. With the introduction and evolution of minimally invasive technologies as cost-effective options with even lower morbidity than open procedures, these approaches allow early and safe return to normal activities.

Common Postoperative Issues

Nowadays, repairs of MPO hernias, whether by an anterior or posterior approach, are performed in the outpatient setting. As patients leave the medical setting immediately after completion of the repair, it is critical to counsel them regarding expected postoperative conditions. It is common for the patient to experience postoperative swelling or ecchymoses in the scrotum, labia, or penis. This can be very alarming to patients, because the swelling and ecchymoses will be dependent and therefore located at some distance from the visible incisions. The use of a scrotal support may help with these symptoms in male patients.

Neuropathic Symptoms

Neuropathic symptoms are much more common following MPO hernia repair, compared with the repair of main abdominal wall hernias. If an open approach is used, a zone of hypoesthesia may be observed at the skin incision. With regrowth of superficial innervation, the patient may notice symptoms of paresthesia such as burning or tingling.

Unfortunately, 5% to 10% of patients will experience chronic pain following MPO hernia repair. Chronic pain is defined as pain at the repair site that persists longer than 12 weeks. There are three nerves that can be entrapped or damaged in the zone of hernia repair. The most notorious of these is the ilioinguinal nerve, which runs within the inguinal canal and along the course of the spermatic cord or round ligament. Patients with injury to this nerve will present with pain radiating to the scrotum or labia, which worsens with sitting for long periods. On exam, there is typically numbness over the hemiscrotum or labia majora and the medial thigh. The ilioinguinal nerve does not pass through the internal inguinal ring and is, therefore, more commonly damaged during an open approach to the inguinal canal. Damage to the genital branch of the genitofemoral nerve will present similarly. The genitofemoral nerve does pass through the internal inguinal ring and is, therefore, most often damaged during a minimally invasive hernia repair. Finally, damage to the lateral femoral cutaneous nerve causes numbness to the anterior and lateral thigh. There are numerous causes for this, mainly related to external compression, but injury to this nerve can also be caused during repair of MPO hernias. Occasionally, patients can feel the mesh used to repair the hernia, which can cause prolonged discomfort at the site.

Orchitis

Restriction of blood flow to or from the testicle may cause orchitis. This is more common in recurrent hernia

repair, because the pampiniform venous plexus will have been compromised in these patients because of scarring from prior repair. The patient may present with a swollen and tender testicle; this must be differentiated from the swelling alone that commonly follows MPO hernia repair. Orchitis is generally self-limiting and nonsteroidal anti-inflammatory drugs (NSAIDs) should be sufficient treatment. It is uncommon to fully devascularize the testicle, because there is collateral circulation from other arteries. In the long term, however, testicular atrophy can be expected in any testicle with compromised circulation.

Pubic Inguinal Pain Syndrome

There are times when a patient will present with groin pain and no clear hernia on exam. This presentation was first recognized in athletes, causing it to historically be called “sports hernia.” Other common terms are *inguinodynia*, *athletic pubalgia*, *hockey groin*, or *Gilmore’s groin*. Typically, it is caused by a strain of the muscles of adduction that insert onto the pubis. There is an extensive differential diagnosis for this syndrome (Table 11-2).

TABLE 11-2 Differential Diagnosis of Inguinodynia	
Type	Examples
Sports/work injuries	Adductor muscle strain Inguinal canal disruption Osteitis pubis
Hip joint injuries	Stress fracture Avulsion fracture Degenerative joint disease Labral tear Femoroacetabular impingement Osteonecrosis
Genitourinary	Round ligament pain Varicocele Prostatitis Orchialgia Urinary tract infection Endometriosis
Gastrointestinal	Intra-abdominal adhesions Inflammatory bowel disease Diverticulitis Irritable bowel syndrome

A detailed history will often demonstrate that the patient acutely felt a tear or a strain when lifting, coughing, or participating in sports that require rapid acceleration. Exacerbating factors need to be elicited, such as the complaint of an ongoing pulling or tearing sensation in the groin with activity. Additionally, sudden movements such as forceful rotation may exacerbate the pain, whereas rest will mitigate the symptoms, although the pain will return with the resumption of activities. In cases of chronic groin pain, there will often be an evolution of symptoms, typically worsening with ongoing activity. Most importantly, it has to be

determined whether the patient has ever felt a groin bulge. All patients should be asked about change in their bowel or bladder habits, because associated pelvic floor weakness could cause constipation or urinary frequency.

The examination should begin with the patient in upright position. If an inguinal hernia is present, it should be easily palpated, especially with a Valsalva maneuver. If no hernia is demonstrated, exam of the groin is repeated in the supine position. The purpose of this is to isolate and demonstrate the injured muscular or tendon insertion points. To evaluate the adductor longus, the hip should be rotated, flexed, and extended with and without resistance. The patient may have pain with digital pressure on the adductor longus insertion with this maneuver. The insertions of the rectus muscle, transversalis fascia, and aponeurosis of the external oblique onto the pubis should be assessed as well. Palpation of these insertion points during a “sit-up” maneuver may be helpful in identifying the injured structure. On examination of the pubic tubercle, pain upon palpation suggests osteitis pubis as the source.

As discussed previously, radiologic studies rarely play a role in diagnosing a patient with a demonstrable inguinal hernia. An ultrasound may be used in the difficult-to-examine groin to rule out a hernia or testicular pathology. A CT can evaluate other pathologies of the groin and is less operator dependent than an ultrasound. MRI, however, is the exam of choice when tendon and muscle injuries are suspected in pubic inguinal pain syndrome. MRI can reveal asymmetric development of the muscles or inflammation of the pubic fascia. If osteitis pubis is suspected, a bone scan should be ordered.

When pain in the inguinal region is the major complaint and a symptomatic hernia is not the primary cause, nonsurgical treatment is the best approach. Numerous studies have demonstrated that pain prior to surgery is the greatest predictor of developing chronic, debilitating pain after surgery. The significance of this cannot be overstated. Nonsurgical management is the next best step and includes NSAIDs, limitation of activity, and physical therapy/rehabilitation. Eventual surgical management of a concurrent inguinal hernia in unresolved groin strain is a decision that requires substantial thought by the surgeon, as well as candid discussion with the patient regarding the likelihood of a positive outcome.

OBTURATOR HERNIA

The obturator hernia is a distinct category of hernia that does not fit well within the categories of abdominal wall or MPO hernias. An obturator hernia is the result of a defect in the pelvic floor at the obturator canal, an area inferior to the MPO (Figure 11-12). There is commonly small bowel herniating through the defect, which causes symptoms of impingement of the obturator nerve. A notorious presentation is a 70-year-old, emaciated, multiparous woman with crampy abdominal pain and medial thigh pain; it is, therefore, nicknamed “the little old lady hernia.”

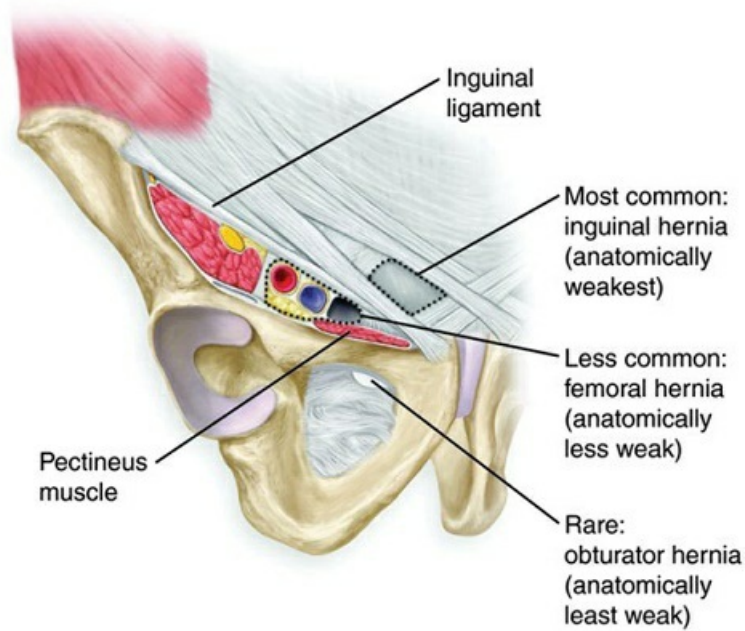

Figure 11-12 Schematic depiction of the relationship of the obturator hernia compared with hernias of the myopectineal orifice. (From Jones DB, Fischer JE. *Master Techniques in Surgery: Hernia*. Philadelphia, PA: Lippincott Williams & Wilkins. Copyright © 2013 By Lippincott Williams & Wilkins, A Wolters Kluwer business.)

The diagnosis of an obturator hernia is difficult and requires a very high level of suspicion, because the hernia is rare and its presentation is intermittent. In the acute setting, the patient may have a severe, concurrent small bowel obstruction. On exam, the patient may have paresthesias or shooting pain on the anteromedial thigh. The pinching of the nerve by the hernia contents is exacerbated by medial rotation of the thigh, a clinical maneuver called the “Howship-Romberg sign.” Rarely, the hernia itself can be felt as a tender mass on rectal exam. Typically, the diagnosis is made by a CT or during surgery for the management of a small bowel obstruction. With the increasing popularity of minimally invasive hernia repair for MPO hernias, asymptomatic, early obturator hernias are being identified more frequently. However, these are not generally repaired independently, but rather at the time of surgical management of a small bowel obstruction.

CONCLUSION

Hernia anatomy, no matter the site, is complex and can be confusing. The most important principles in this chapter relate to the identification of hernias that require surgical attention for elective or emergent repair, the understanding of how to reduce patient risk factors prior to surgery, and the complications that can occur postoperatively. These concepts will be clearest with a good understanding of the anatomy. However, they are universal for hernias of the main abdominal wall, MPO, and obturator canal equally.

SUGGESTED READINGS

American College of Surgeons. ACS Surgical Risk Calculator. <http://riskcalculator.facs.org/RiskCalculator/>. Accessed May, 2018.

- Augenstein VA, Colavita PD, Wormer BA, et al. CeDAR: Carolinas equation for determining associated risks. *J Am Coll Surg*. 2015;221(4):S65–S66.
- Ellatar O, Choi HR, Dills VD, et al. Groin injuries (athletic pubalgia) and return to play. *Sports Health*. 2016;8(4):313–323.
- HerniaSurge Group. International guidelines for groin hernia management. *Hernia*. 2018;22(1):1–165.

Sample Questions

Questions

Choose the best answer for each question.

1. A 57-year-old male construction worker presents to the office with a complaint of a bulge of his midline abdominal wall. He first noticed it about 2 years after he underwent an uncomplicated open splenectomy following a fall at work. He reports that the bulge has been getting larger, and he will have an occasional slight pain at the site with heavy lifting. He was diagnosed with diabetes mellitus 2 weeks ago and started to take an oral hypoglycemic agent last week, and is a current smoker. He is obese. Physical exam confirms an easily reducible incisional hernia with a palpable defect of 6 cm. What is the next best step in his care?
 - A. CT of the abdomen and pelvis for operative planning
 - B. Optimizing modifiable risk factors to reduce postoperative complications
 - C. Elective open hernia repair with biologic mesh
 - D. Emergent open hernia repair due to the risk of strangulation
 - E. TAP block to alleviate the patient's discomfort
2. A 42-year-old female presents to the office with a complaint of a bulge of her upper midline abdominal wall. Her medical history consists of spontaneous vaginal delivery of full-term triplets. She reports that the bulge has become more prominent since recovering from the birth of her children, but she otherwise has no complaints. Physical exam reveals an otherwise thin woman with a midline abdominal bulge on Valsalva and laterally displaced rectus muscles, but there is no visible or palpable mass or hernia defect. In addition to ordering CT of the abdomen and pelvis for confirmation, how should this patient best be counseled?
 - A. Reassure her that as you cannot feel the defect, it must be small and watchful waiting is appropriate.
 - B. Inform her that you are concerned about the presence of Spigelian hernia.
 - C. Reassure her that her condition is not a true abdominal wall defect and requires no intervention.
 - D. Inform her that you will need optimize her risk factors prior to hernia repair.
 - E. Ask her to take time off from work to minimize her chances of incarceration.
3. A 27-year-old man presents to the emergency department for severe abdominal pain located at his umbilicus over the last 4 hours. He reports having a bulge at his umbilicus for 3 years, which

would “come and go,” but is now “stuck.” His temperature is 101.7°F, his heart rate is 115 beats/minute, and his blood pressure is 143/92 mm Hg. His physical exam reveals a softly distended abdomen with severe tenderness to palpation at a 5 cm bulge effacing the umbilicus. The skin overlying the bulge has a purple discoloration. His white blood cell (WBC) count and lactate are elevated. What is the next best step in his management?

- A. Admit the patient to the hospital for observation.
 - B. Administer narcotics for pain control and acetaminophen for fever.
 - C. Plan for elective hernia repair with biologic mesh.
 - D. Administer sedation for manual hernia reduction.
 - E. Transfer the patient to the operating room for emergent exploration.
4. A 65-year-old woman presents to the clinic with a complaint of a bulge in her left lower quadrant. She reports that she has some mild, persistent discomfort at the site. She has a history of end colostomy for perforated diverticulitis, which was reversed 5 years ago. Physical exam reveals an incarcerated hernia underlying her stoma site scar with a palpable defect of 2 cm. The patient reports she would prefer to not have another surgery. What is important for her to understand regarding a nonoperative approach in her case?
- A. She is at a higher risk for infection, because this is the site of a prior stoma.
 - B. She is at a higher risk for complications, because the hernia is incarcerated.
 - C. She is at a higher risk for complications, because the hernia is not on the midline.
 - D. She is at a higher risk for the hernia enlarging, because it is not on the midline.
 - E. She is at a higher risk for strangulation because of her age.
5. A 39-year-old man presents to the office for consultation regarding repair of his incisional hernia. The hernia occurred after an exploratory laparotomy following a motor vehicle collision, and is increasingly painful with activity. His past medical history consists of well-controlled asthma requiring a rescue inhaler once a month, and diabetes mellitus with a recent hemoglobin A1C of 6.5%. He is sedentary and enjoys playing video games. Physical exam reveals a body mass index of 44.2 kg/m², and a periumbilical midline bulge that is reducible. Which of this patient’s factors predict a higher risk of hernia recurrence after repair?
- A. Prior surgery due to trauma
 - B. Increased coughing due to asthma
 - C. Presence of diabetes mellitus
 - D. Low activity level
 - E. Morbid obesity

Answers and Explanations

1. Answer: B

Prehabilitation and reduction of modifiable risk factors are critical in planning for repair of asymptomatic or minimally symptomatic hernias. For this man, weight management will reduce morbidity and the risk

of recurrence, smoking cessation will assist wound healing, and his hemoglobin A1C must be <7.4 prior to elective repair of his hernia. CT is not necessary in this first-time hernia. There are no issues of contamination to suggest that biologic mesh should be used. Emergent repair is not necessary for a reducible hernia. TAP block is used for pain control in the postoperative setting. For more information on this topic, please see the section on Patient Factors.

2. Answer: C

This woman has rectus diastasis, as shown by the physical exam finding of a midline bulge with lateral displacement of the rectus muscles and the absence of a hernia defect. She was at risk for this condition because of her prior pregnancy. Rectus diastasis is not a condition requiring surgical repair, and therefore, she can be reassured and does not require optimization of risk factors. Also, because diastasis has no true defect of the abdominal wall, there is no chance of incarceration. Small hernia defects are at a higher risk of complications, and watchful waiting may not be appropriate. Although a Spigelian hernia would not have a palpable defect, it is located off the midline. For more information on this topic, please see the section on Main Hernia Types.

3. Answer: E

This man has an acutely incarcerated hernia. However, his fever, tachycardia, skin discoloration, and elevated WBC count and lactate are extremely concerning for strangulation of hernia contents. Therefore, he requires emergent operative intervention, and the hernia should not be reduced for fear of reducing ischemic or necrotic tissue back into the abdomen. Observation is appropriate after manual reduction of an acutely incarcerated hernia in a non-ill-appearing patient. Symptomatic control with acetaminophen and narcotics will not resolve the primary issue, and strangulation of the contents prevents consideration of elective hernia repair. For more information on this topic, please see the section on Clinical Presentation.

4. Answer: B

This woman has an incisional hernia, which has all the same risk factors of any other hernia of the main abdominal wall. The patient's age and the hernia location off the midline do not impart any increased risks. The increased risk of infection is present only with active (current) contamination, not a history of bowel spillage from the stoma at the site. The fact that the hernia is incarcerated means it is at higher risk for bowel obstruction or strangulation than a reducible hernia. The patient must understand her increased risk in order to proceed with observation. For more information on this topic, please see the section on Clinical Considerations under the heading "Abdominal Wall Hernias."

5. Answer: E

Modifiable risk factors must be minimized prior to elective hernia repair. However, both this man's asthma and diabetes are very well controlled, and improvement is unlikely to be made. Low activity level will reduce, not increase, his risk of recurrence. The reason for his prior surgery, a traumatic injury, does not affect recurrence risk. Morbid obesity, on the contrary, is the largest risk factor affecting recurrence rate after hernia repair. For more information on this topic, please see the section on Patient Factors.

Esophagus

Emily Speer, James N. Lau, and James A. McCoy

The esophagus connects the oropharynx to the stomach. The complex anatomy and physiology of the esophagus belie its simple function as a conduit for passage of oral contents into the stomach. Regardless of the medical specialty chosen, the future physician will likely encounter a clinical situation where knowledge of esophageal diseases will prove useful. Although this chapter covers various topics on esophageal disease, the medical student should focus on the workup and management of three commonly encountered esophageal diseases; they are gastroesophageal reflux disease (GERD), esophageal carcinoma, and esophageal perforation.

ANATOMY

General Anatomy

The esophagus, a muscular alimentary tube of approximately 25 cm length, connects the pharynx to the stomach. The esophagus starts at the level of the cricoid cartilage (level of the 6th cervical vertebra) and ends just below the diaphragm (level of the 11th thoracic vertebra). It can be subdivided into four segments, the cervical esophagus (3 to 5 cm long), the proximal and middle thoracic esophagus (18 to 22 cm long), and the distal abdominal esophagus (3 to 6 cm long). For endoscopic mapping purposes, the esophagus starts at around 15 cm from the incisors and ends at about 40 cm from the incisors. It traverses the thorax in the posterior mediastinum. Structures closely associated with the esophagus include the trachea and left atrium (both anterior to the esophagus) and the descending thoracic aorta. The aorta travels along the left of the esophagus and then swings posterior to the esophagus as it passes through the diaphragm (Figure 12-1). Because the aorta runs along the left side of the esophagus, most surgical approaches to the esophagus are performed through a right thoracotomy (Figure 12-2).



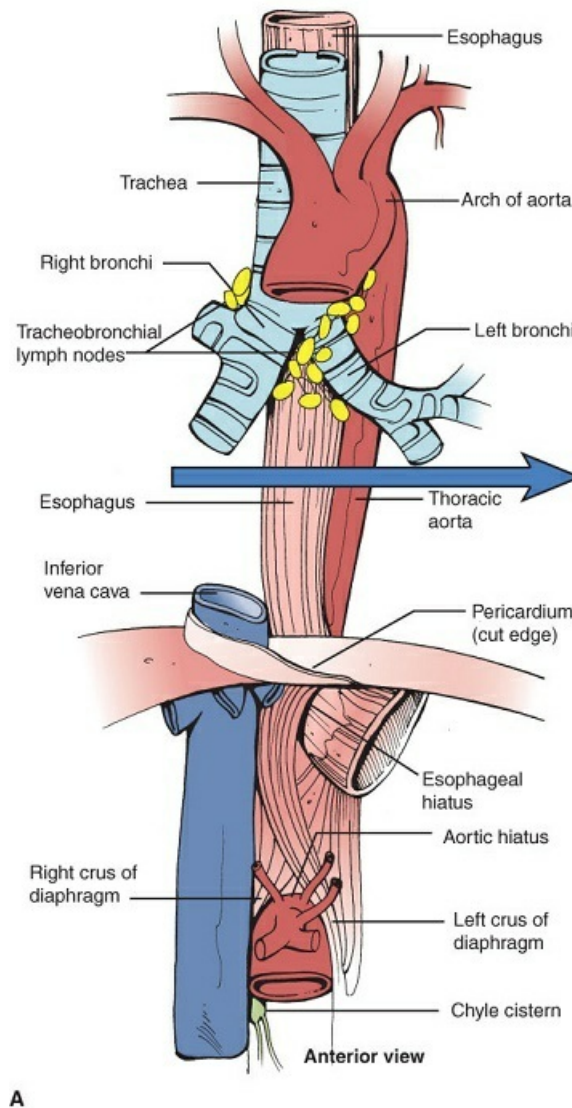

CT Scan Cross-Section



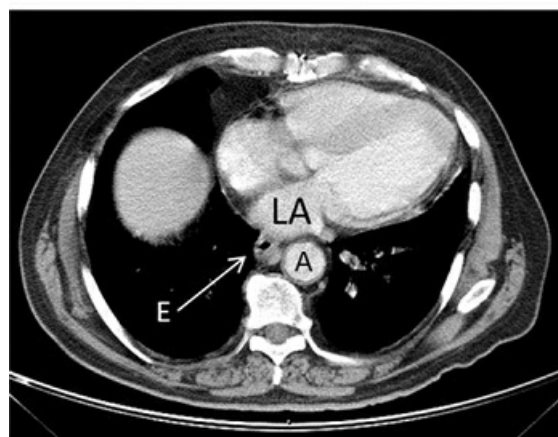

E: esophagus
A: aorta
LA: left atrium

B

Figure 12-1 A, Anterior view with the lung and the heart removed to expose the posterior mediastinum where

the esophagus and the aorta run. **B**, Computed tomography scan shows cross-sectional cut at the shown level with the aorta on the left and the heart anterior of the esophagus. (A, Reprinted with permission from Fischer JE, Jones DB, Pomposelli FB, et al. *Fischer's Mastery of Surgery*. 6th ed. Philadelphia, PA: Lippincott Williams & Wilkins; 2012:793.)

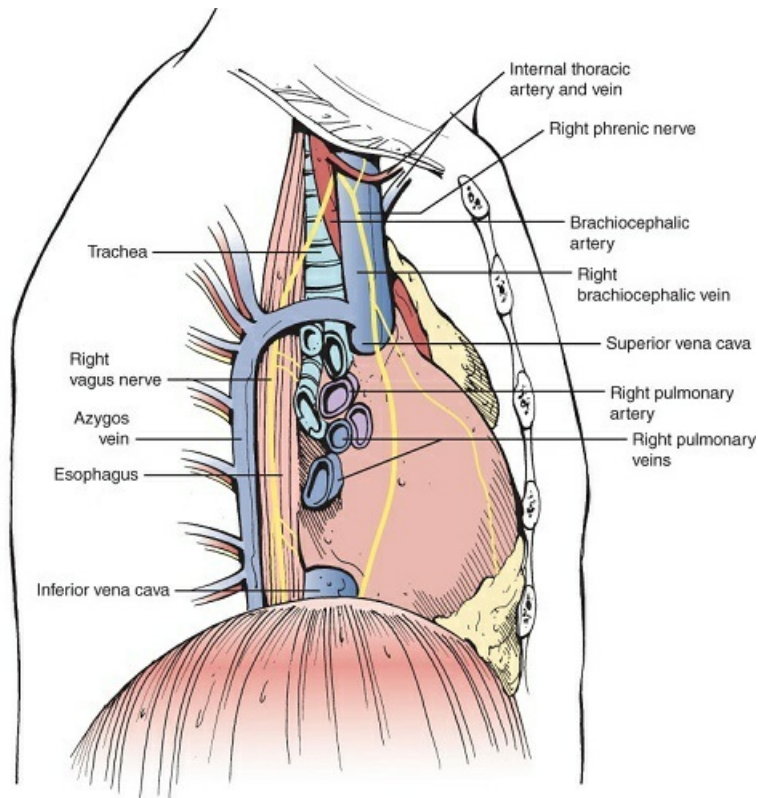

Figure 12-2 Esophageal anatomy from a surgeon's perspective. Through a right thoracotomy, most of the thoracic esophagus is accessible. As a result, proximal and mid-thoracic esophageal lesions are best approached through the right chest. (Reprinted with permission from Fischer JE, Jones DB, Pomposelli FB, et al. *Fischer's Mastery of Surgery*. 6th ed. Philadelphia, PA: Lippincott Williams & Wilkins; 2012:793.)

Three anatomic areas of esophageal narrowing are of clinical significance, because ingested foreign bodies often lodge there and food impaction can occur there. They include the proximal esophagus at the level of the cricopharyngeus muscle, the midesophagus at the level of the aortic arch, and a distal narrowing at the level of the diaphragm (Figure 12-3). There are two functional sphincters in the esophagus: an upper esophageal sphincter (UES), at the level of the cricopharyngeus muscle, and a lower esophageal sphincter (LES), between the esophagus and the stomach.

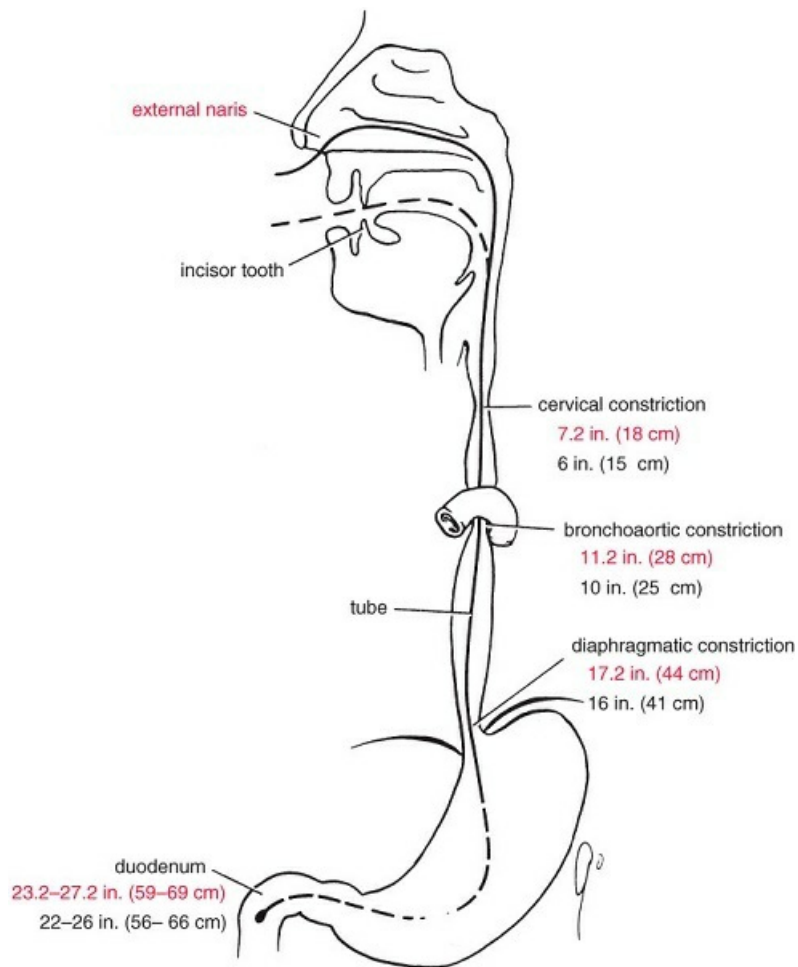

Figure 12-3 Shown are three areas of normally occurring esophageal constriction where foreign bodies and food impaction have a tendency to become lodged. (Reprinted with permission from Snell R. *Clinical Anatomy*. 4th ed. Philadelphia, PA: Lippincott Williams & Wilkins; 2003.)

Arterial Supply

The cervical esophagus is supplied by the inferior thyroid artery from the thyrocervical trunk artery. The thoracic esophagus is supplied by the bronchial arteries and smaller esophageal arteries from the thoracic aorta. The distal esophagus is supplied by branches of the left gastric artery (Figure 12-4).

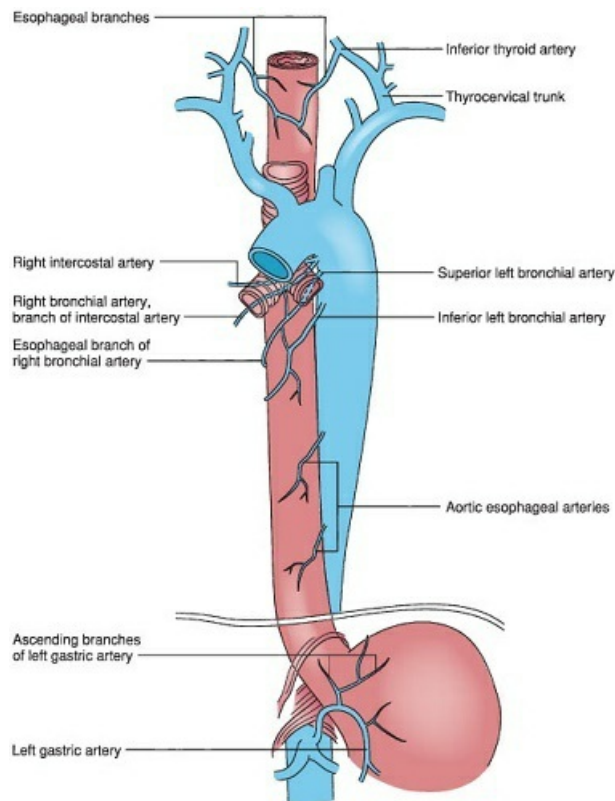

Figure 12-4 Arterial supply to the esophagus. The thoracic esophagus is supplied by multiple small branches arising from the descending thoracic aorta. Because of the small size of these arterial vessels, blunt and “blind” dissection of the esophagus is possible without the risk for severe bleeding. (Reprinted with permission from Mulholland MW, Lillemoe KD, Doherty GM, et al. *Greenfield's Surgery*. 4th ed. Philadelphia, PA: Lippincott Williams & Wilkins; 2006.)

Venous Drainage

The cervical esophagus drains mainly through the inferior thyroid vein. The thoracic esophagus drains mainly through the azygos vein and hemiazygos vein. The distal esophagus is drained through the coronary and left gastric vein, which drain into the portal venous system (Figure 12-5). In liver cirrhosis with portal vein hypertension, the lower esophageal venous plexus provides collateral drainage from the portal venous system to the azygos veins, leading to esophageal varices.

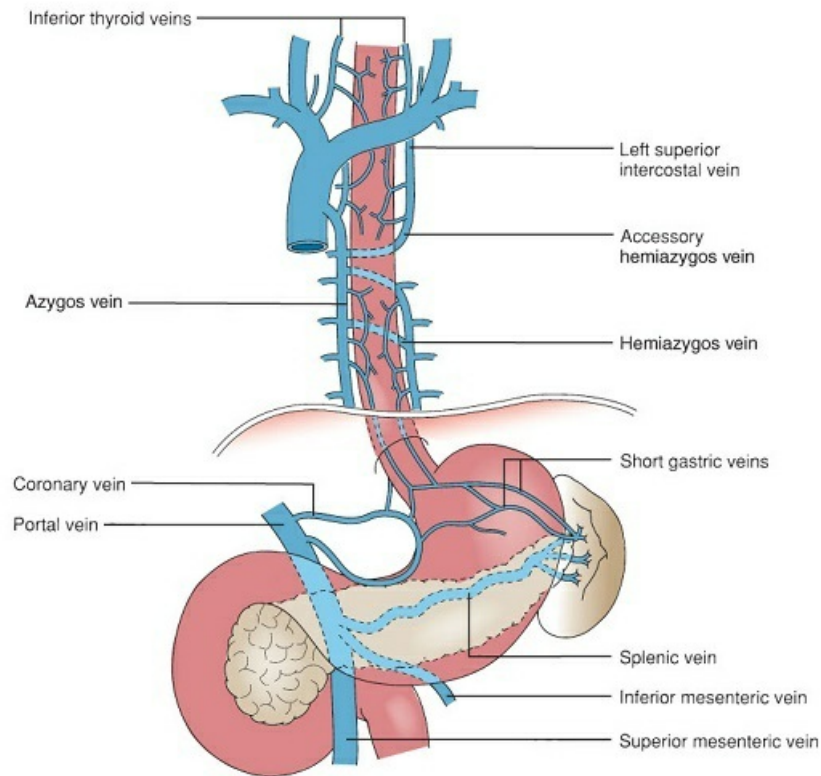

Figure 12-5 Venous drainage of the esophagus. Most of the drainage occurs through the azygos vein system, which communicates with the portal venous system via the coronary and short gastric veins. In portal vein hypertension, these collaterals enlarge and can lead to esophageal varices. (Reprinted with permission from Mulholland MW, Lillemoe KD, Doherty GM, et al. *Greenfield's Surgery*. 4th ed. Philadelphia, PA: Lippincott Williams & Wilkins; 2006.)

Lymphatic Drainage

Lymphatics from the cervical esophagus drain into the deep cervical (jugular) lymph nodes. The thoracic esophagus drains into lymph nodes found in the posterior mediastinum, such as the paratracheal and pulmonary hilar lymph nodes. The distal esophagus drains into the celiac, left gastric, and parahiatal lymph nodes (Figure 12-6). In esophageal carcinoma, initial lymph node spread is determined by the location of the tumor.

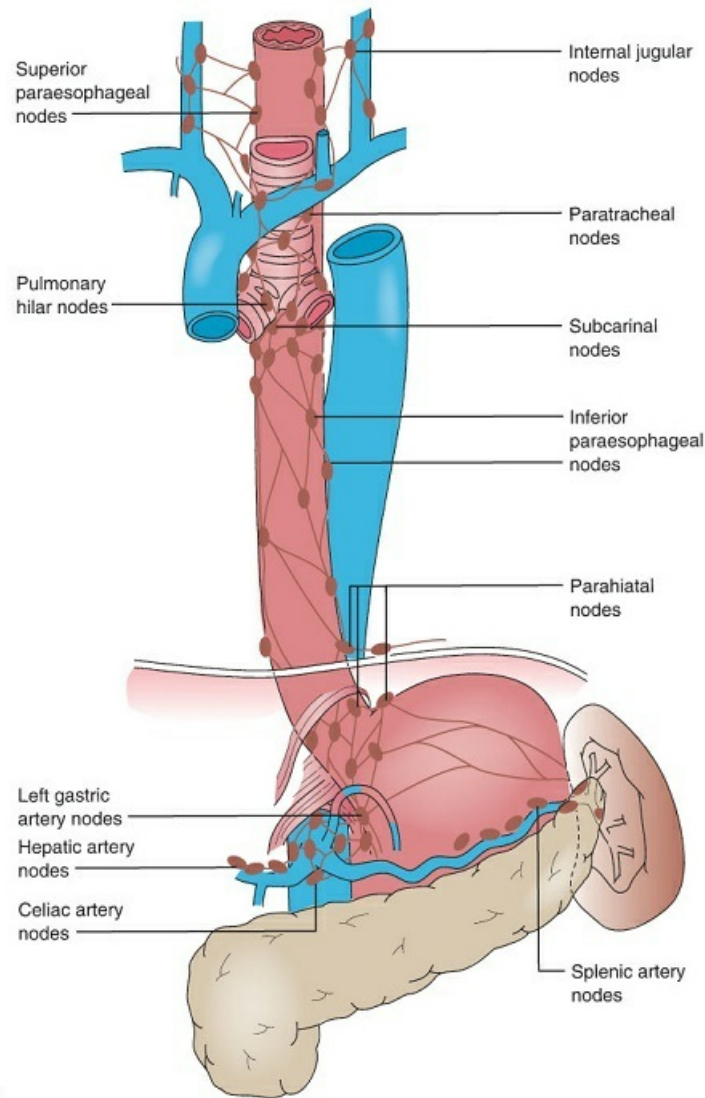

Figure 12-6 Lymphatic drainage of the esophagus. Lymphatic drainage and tumor spread from distal esophageal cancer occur to the inferior paraesophageal and celiac lymph nodes, whereas the proximal/midesophageal cancers spread to superior paraesophageal, paratracheal, and internal jugular lymph nodes. (Reprinted with permission from Mulholland MW, Lillemoe KD, Doherty GM, et al. *Greenfield's Surgery*. 4th ed. Philadelphia, PA: Lippincott Williams & Wilkins; 2006.)

Innervation

Innervation of the esophagus is based on the autonomic nervous system with sympathetic and parasympathetic fibers exerting opposing effects. The proximal esophagus receives its nerve fibers through the recurrent laryngeal nerves of the vagus nerve and cervical sympathetic chain. Damage to the recurrent nerve disrupts not only the vocal cords but also the swallowing mechanism of the upper esophagus, increasing the risk of aspiration. The mid- and distal esophagus receives autonomic innervations from the vagus and thoracic sympathetic chain. An intramural nerve plexus of sympathetic and parasympathetic fibers is located in the muscularis propria, between the circular and longitudinal muscle layers (myenteric plexus). The myenteric plexus controls peristaltic activity of the esophagus and, when damaged, can lead to achalasia (failure of the

LES muscle to relax along with esophageal body aperistalsis). Afferent visceral pain fibers of the esophagus travel via sympathetic fibers to the upper thoracic spinal cord, sharing a similar pathway with cardiac sensory fibers. As a result, pain from the heart (angina) can resemble esophageal pain (spasm, acid reflux). The motor innervation of the esophagus is supplied through the vagus.

Histology

The esophageal wall consists of four main layers. They include (1) mucosa (containing a layer of superficial and deep mucosa), (2) submucosa, (3) muscularis propria (made up of two layers, an inner circular layer and an outer longitudinal layer), and (4) adventitia (paraesophageal tissue). The esophagus does not have a serosal layer, unlike most of the gastrointestinal (GI) tract. On endoscopic ultrasound (EUS) imaging, the esophagus is seen as five discrete boundaries, correlating to the two layers of the mucosa: (1) superficial mucosa and (2) deep mucosa, (3) submucosa, (4) muscularis propria, and (5) adventitia (Figure 12-7). The muscularis propria layer of the esophagus transitions from striated muscle fibers (proximal 1/3) to smooth muscle fibers (distal 2/3). The entire length of the esophagus is normally lined with nonkeratinizing stratified squamous epithelium, whereas the immediately downstream proximal stomach is lined with gastric oxyntic mucosa. In GERD, there is abnormal reflux of gastric contents into the distal esophagus, which can lead to abnormal transformation of normal squamous epithelial cells into metaplastic intestinal columnar cells (Barrett's esophagus) (Figure 12-8).

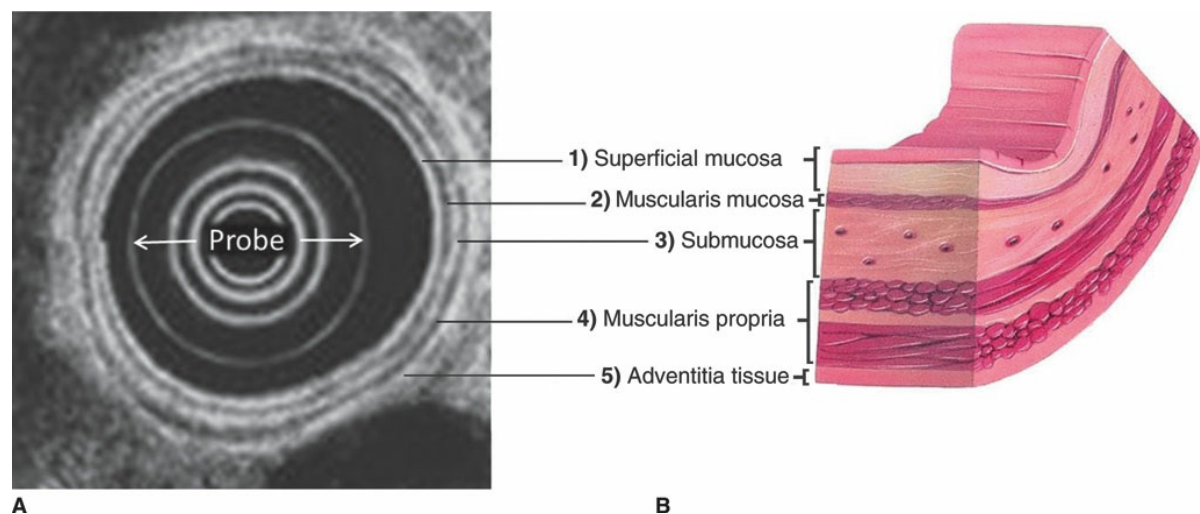

Figure 12-7 A, Endoscopic ultrasound (EUS) of the esophagus. B, The five histologic layers of the esophagus correlating with those seen on the ultrasound. EUS provides an accurate picture of the depth of tumor wall invasion, an important step in staging esophageal cancers.

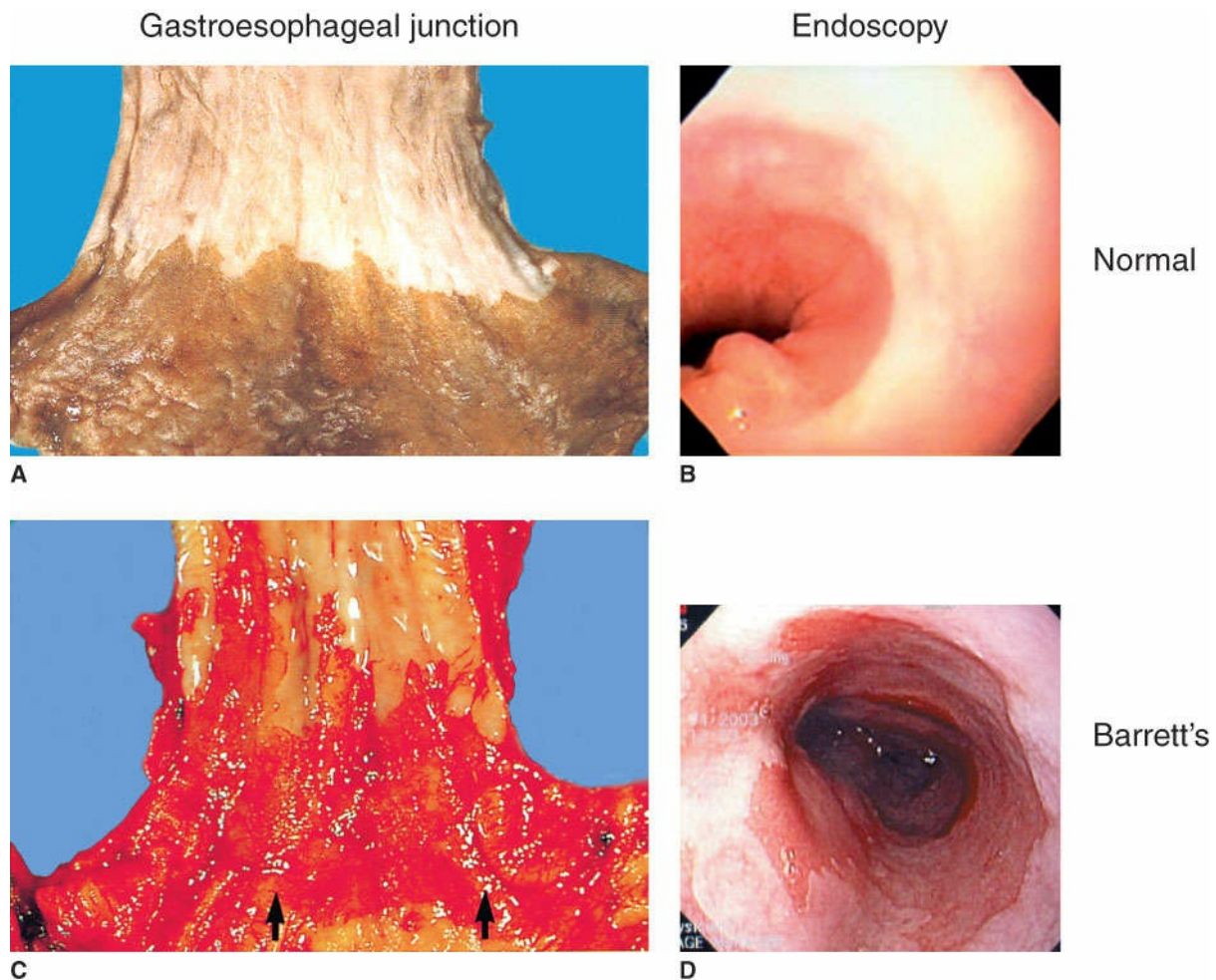

Figure 12-8 Photographs showing the normal demarcated squamocolumnar junction of the gastroesophageal junction when compared with the abnormal Barrett's columnar cell esophagitis (seen in gastroesophageal reflux disease). **A and B**, The anatomic and endoscopic appearance of a normal demarcated squamocolumnar junction. **C and D**, Barrett's esophagus, where "tongues" of abnormal pink columnar cells are seen invading into the whitish normal squamous tissue zone. (A and C, Reprinted with permission from Mills SC. *Histology for Pathologists*. 3rd ed. Philadelphia, PA: Lippincott Williams & Wilkins; 2007. B, Reprinted with permission from Fischer JE, Jones DB, Pomposelli FB, et al. *Fischer's Mastery of Surgery*. 6th ed. Philadelphia, PA: Lippincott Williams & Wilkins; 2012:796. D, Reprinted with permission from Mulholland MW, Lillemoe KD, Doherty GM, et al, eds. *Greenfield's Surgery*. 4th ed. Philadelphia, PA: Lippincott Williams & Wilkins; 2006.)

PHYSIOLOGY

At rest, most of the esophagus is in a relaxed state, except for the UES and LES where resting pressures are high (30 to 120 mm Hg for the UES and 15 to 30 mm Hg for the LES). The resting high pressure of the LES helps prevent reflux and regurgitation of digestive material backup into the esophagus. The swallowing mechanism is voluntarily initiated from the nucleus ambiguus (located in the medulla). When the swallowing mechanism is initiated, there is temporary relaxation of the UES, allowing the food to enter the upper esophagus. The bolus is propelled down the esophagus by a primary peristaltic wave. The LES relaxes in

anticipation of the food bolus, allowing the food to enter the stomach. After passage of the bolus, the LES returns to its normal high resting pressure, preventing reflux of stomach contents.

Normally, swallowing a bolus of food causes a primary peristaltic wave. Secondary peristaltic waves are not part of the normal swallowing mechanism but occur with esophageal dilatation or irritation, or if there is obstruction that prevents bolus progression. It is believed to represent a “backup” clearing process of residual material in the esophagus after the swallowing process. Tertiary waves are abnormal, nonpropulsive “fibrillation” of the esophagus. Figure 12-9 shows the typical peristaltic activity initiated by the swallow mechanism and the method of intraluminal manometry to record this process.

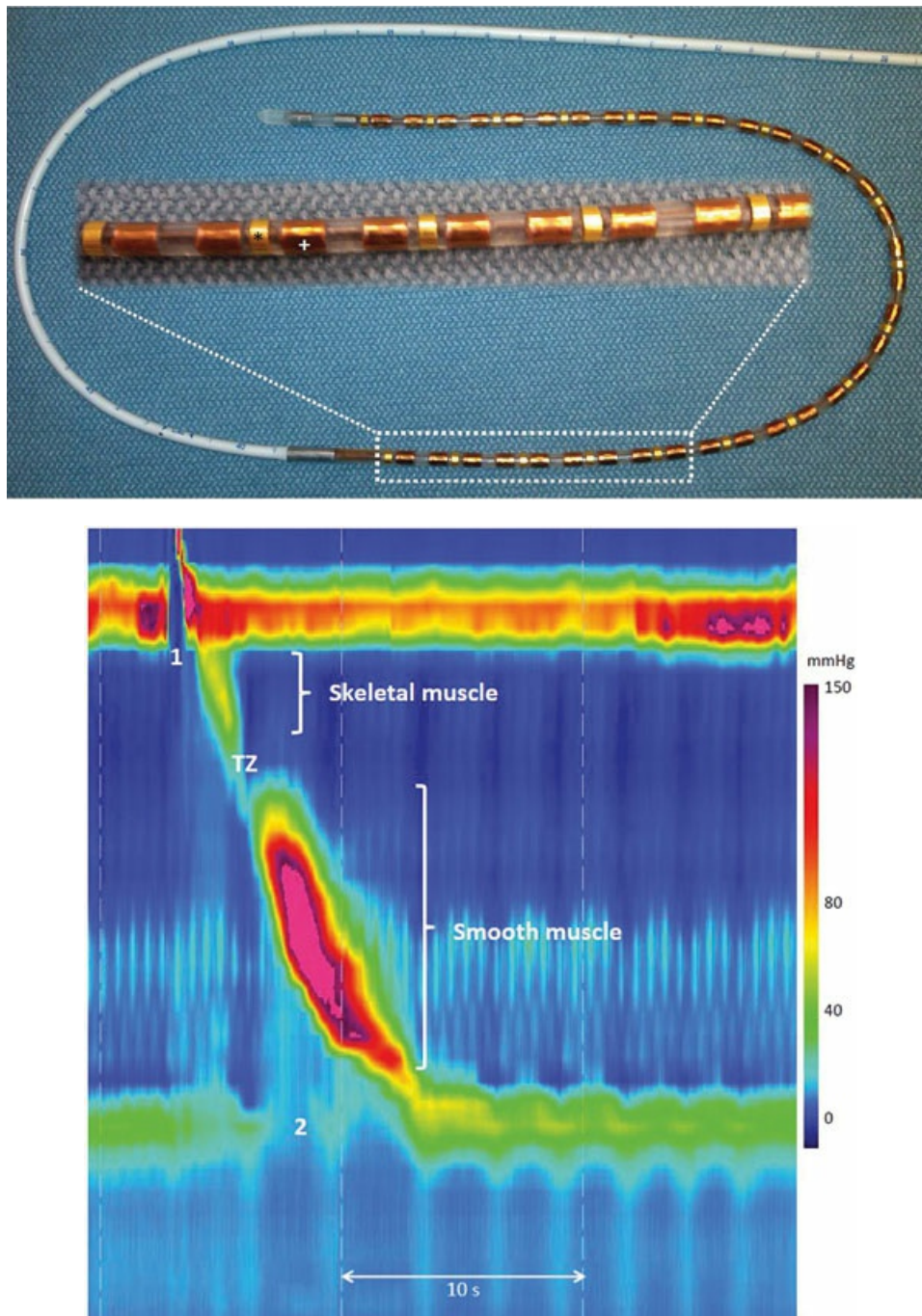

Figure 12-9 The technique for recording esophageal peristaltic activity. A, A catheter with multilevel pressure

transducers is inserted into the esophagus to temporally measure intraluminal pressures during swallows. B, Actual recordings of esophageal activity at different levels during dry swallow. (Reprinted with permission from Swanstrom LL, Soper NJ. *Mastery of Endoscopic and Laparoscopic Surgery*. 4th ed. Philadelphia, PA: Lippincott Williams & Wilkins; 2013; Figures 7-6 and 7-8.)

ESOPHAGEAL DISORDERS: CLINICAL PRESENTATION AND SIGNS

Detecting esophageal disorders requires meticulous attention to the symptoms described by the patient because they may be manifestations of disease in other organ systems (e.g., angina pectoris or asthma) or signs of a systemic problem (e.g., collagen vascular or neurologic disorders). To better assess the patient, the student should become familiar with several terms.

Difficulty with the transition of ingested substances from the mouth to the stomach is called “dysphagia.” The patient usually complains that food becomes “stuck” and is often able to define the point of obstruction. Dysphagia can occur with both liquids and solids, and pain is usually not a component of the process. Odynophagia is painful swallowing. It can be caused by esophageal infection (e.g., *Candida* esophagitis, cytomegalovirus, or herpesvirus infection), a foreign body in the esophagus, or injury to the esophagus. Globus hystericus is a “lump in the throat”; these patients must be evaluated carefully because the sensation may represent a mass lesion and not a psychological symptom.

Heartburn is a burning sensation that rises up into the chest or throat. Reflux or regurgitation is a sensation of fluid or liquid from the stomach coming up into the throat. Both are symptoms of GERD, but they do not necessarily secure the diagnosis of true GERD, because they can also be associated with achalasia, functional heartburn (hypersensitive esophagus), and esophageal strictures. In exploring the diagnosis of GERD, it is best to allow patients to describe their symptom complex in their own words. Heartburn that spontaneously disappears over a period of months without therapy may be a sign of a severe disease process (e.g., esophageal stricture or carcinoma).

Recurrent episodes of bronchitis or pneumonia, particularly in the very young and the elderly, may be signs of recurrent aspiration of esophageal or gastric contents because of esophageal obstruction, congenital malformation, diverticula, large hiatal hernias, or esophageal motility disorders. Esophageal disease must also be considered in the differential diagnosis of anemia and bleeding. Ulcerative esophagitis is the most common cause of esophageal bleeding and usually causes occult blood in the stool.

Hiccup, or singultus, is a sign of diaphragmatic irritation and may indicate a diaphragmatic hernia, acute gastric dilation, or subendocardial myocardial infarction.

Esophageal disease may cause signs and symptoms that are often indistinguishable from those of angina pectoris because of the common sensory pathway of the esophageal and cardiac sympathetic nerves. Some historical features may help differentiate between the two disease processes. Symptoms related to the esophagus are typically aggravated by changes in body position, particularly bending over. The symptoms are relieved by belching and only marginally relieved by nitroglycerin (although it can significantly relieve symptoms of spastic esophageal disorders such as distal esophageal spasm). In any case, cardiac and esophageal evaluation must proceed simultaneously because myocardial ischemia and esophagitis are both common diseases.

DIAGNOSTIC EVALUATION OF THE ESOPHAGUS

Barium Esophagography

In most cases, a contrast esophagram is the first study obtained for the workup of esophageal dysphagia, regurgitation, or heartburn. The patient swallows barium plus or minus a 13-mm barium tablet, while monitored with real-time video, to grossly assess esophageal motility and to look for hiatal hernias, diverticula, or obstruction. When a hiatal hernia is suspected, video recording is performed in various positions to increase intra-abdominal pressures, maximizing the yield for identifying the presence of the hernia. Barium study also provides a good visualization of any esophageal structural disease. Because of its general availability and usefulness in identifying motility and structural disorders, the esophagram is the preferred initial study.

Esophageal Manometry

Esophageal manometry allows for direct, simultaneous measurement of intraluminal pressures at multiple levels. Manometry study is used to assess the function of both the UES and LES, and it also identifies esophageal body contraction abnormalities seen in esophageal motility disorders. Esophageal manometry is performed by nasally inserting a tube containing multiple levels of water-filled or solid-state pressure transducers into the esophageal lumen. Peristaltic wave activity and sphincter function are studied by measuring intraluminal pressure along the esophagus during “wet” swallows with water and “viscous” swallows with a thicker solution (see Figure 12-9). Manometry is indicated in the workup of achalasia, esophageal spasm, and GERD.

Esophageal pH Monitoring

The monitoring of distal esophageal pH is the gold standard for securing the diagnosis of GERD. This is performed in a 24-hour outpatient study, where a pH probe sensor is inserted via a nasal catheter to the level just above the LES. The patient is then encouraged to go through a “normal day,” with routine meals and activities, while both proximal and distal esophageal pH is monitored continuously (Figure 12-10). Using these nasal catheter probes (called pH/impedance probes), both acid and nonacid reflux can be measured. Wireless technology has made pH probe transducers (inserted endoscopically) more tolerable for patients. Because of the greater comfort, these wireless pH probes can be left in longer (allowing for studies of up to 48 to 96 hours), increasing the yield for detecting acid reflux. However, nonacid reflux cannot currently be measured using these devices. Additionally, acid exposure can be measured only in the location of the esophagus in which the device is implanted (whereas the nasal catheter probes can measure reflux exposure in the proximal and distal esophagus simultaneously). Proton pump inhibitors (PPIs) and H₂ blockers are discontinued for approximately 7 days before a pH study for GERD is performed.



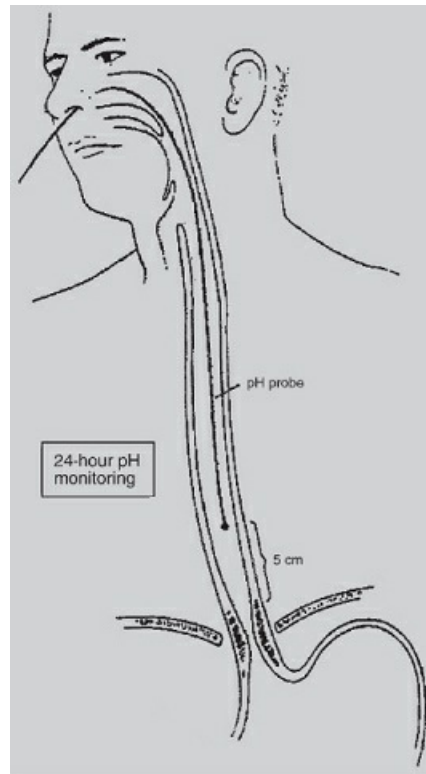

A



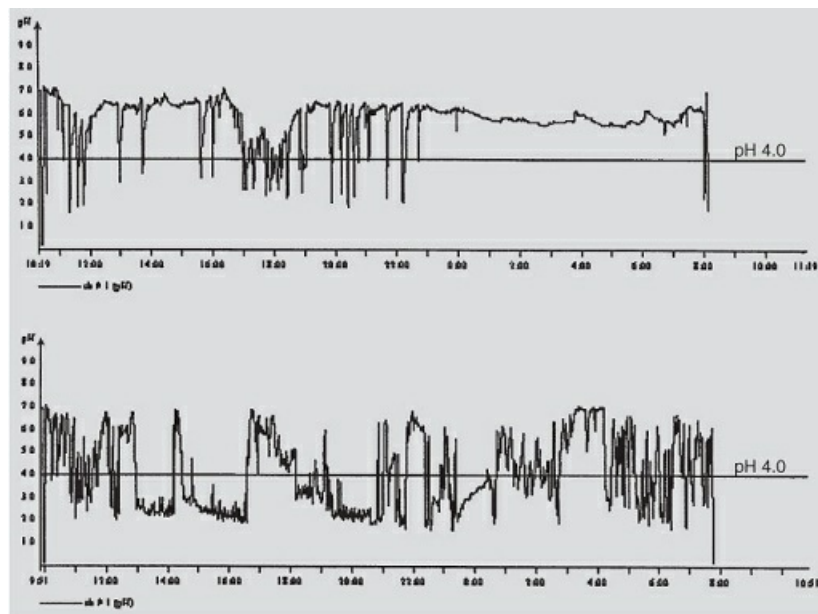

B

Figure 12-10 A 24-hour pH monitoring study. A, A pH electrode is inserted nasally and positioned 5 cm above the lower esophageal sphincter. B, pH tracings in patients with abnormal acid reflux. In the upper tracing, short episodes of pH <4.0 (*line*) suggest defective lower esophageal function. In the lower tracing, the episodes of pH <4.0 (*line*) are prolonged, suggesting poor esophageal clearance of acid reflux. (Reprinted from Shields TW, Locicero J, Reed CE, Feins RH. *General Thoracic Surgery*. 7th ed. Philadelphia, PA: Lippincott Williams & Wilkins; 2009:1713, 1709, with permission.)

The 24-hour pH study is used to collect six measures of abnormal pH (<4) exposure in the distal

esophagus. They include (1) percentage of total time with pH <4, (2) percentage of upright time with pH <4, (3) percentage of supine time with pH <4.0, (4) number of episodes with pH <4, (5) number of episodes more than 5 minutes with pH <4, and (6) longest episode (in minutes) with pH <4. The patient's results are compared with those of normal subjects, and a composite score is calculated on the basis of "normal" mean and the standard deviation values of these measures. This composite score is commonly known as the DeMeester score. A DeMeester score >14.72 is believed to be very specific in identifying the patient who would benefit from antireflux surgery.

Imaging Studies

Compared with other available studies, computed tomography (CT) and magnetic resonance imaging (MRI) provide limited additional information when assessing for esophageal disease. Esophagram, endoscopy, and EUS provide superior local structural evaluation of the esophagus. However, CT and MRI can provide a useful assessment of distant metastasis in esophageal carcinoma, especially when combined with positron emission tomography (PET) scanning (an important step in the staging of esophageal cancer). CT and MRI can provide some information regarding disease involvement of surrounding structures, such as the aorta, trachea, and lymph nodes. It should be emphasized that apparent involvement of these structures on CT scan does not alone exclude surgical resectability, because it is difficult to differentiate between inflammatory changes and direct carcinomatous invasion. The CT scan with on-table contrast swallow is useful in the workup of suspected esophageal perforation, as is a standard chest x-ray showing a left-sided pleural effusion.

Upper Endoscopy

Direct endoscopic examination of the esophagus is mandatory for all esophageal diseases. It has a role in the diagnosis and treatment of various esophageal diseases. Endoscopy allows for direct visualization of any pathology, and it provides access for biopsies. Through endoscopy, the physician can perform dilatations of strictures and inject pharmacologic agents to treat varices and LES disorders. When esophageal diverticular disease is suspected, or in severe caustic esophageal injury, endoscopy is performed with caution, because there is increased risk for perforation. In GERD, endoscopic examination is used to evaluate the extent of reflux esophagitis, look for the presence of Barrett's esophagus and/or dysplasia, delineate the anatomy of hernias, and much more. Advanced endoscopy techniques can now also be used to perform incisionless surgeries, such as endoscopic cricopharyngeal myotomy for Zenker's diverticuli and per oral endoscopic myotomy (POEM) for achalasia.

Endoscopic Ultrasound

EUS of the esophagus is used to obtain detailed imaging of esophageal wall and adjacent lymph node pathology. To perform EUS, an ultrasound probe is introduced endoscopically to the area of interest. Detailed imaging of the esophageal wall is seen as five discrete layers, and any adjacent lymph nodes can also be visualized for guided biopsy. EUS is used in the staging workup of esophageal cancer. With EUS, tumor depth and invasion can be evaluated for T staging, and abnormal lymph nodes can be located for fine-needle aspiration N staging (Figure 12-11). EUS is also useful in identifying other intramural lesions, such as

[illegible]

ESOPHAGEAL DISEASES

287

and techniques can be applied to almost any esophageal pathology.

Gastroesophageal Reflux Disease

Gastroesophageal reflux is the backward flow of gastric contents into the distal esophagus, past the LES. Occasional reflux of gastric contents into the distal esophagus is seen as a “physiologically normal” process, which makes the distinction between “normal” and “pathologic” GERD difficult to define. GERD is caused primarily by an incompetent LES. LES competence depends on total sphincter length, resting pressure, and intra-abdominal length. Poor LES function is commonly caused by prolapse into the chest, as in a hiatal hernia, increased intragastric pressures, food- or drug-induced LES relaxation, or esophageal motility disorders. Although GERD is frequently associated with a hiatal hernia, not all patients with GERD have a hiatal hernia (numbers vary between 50% and 90%), and not all patients with hiatal hernia have GERD (numbers vary between 13% and 84%).

GERD symptoms can be classified into two subtypes: typical and atypical. The typical symptoms of GERD are heartburn and regurgitation. These symptoms (along with a positive response to antireflux medications) are the strongest predictors of good response to antireflux surgery in patients with abnormal pH/impedance results. Atypical symptoms of GERD (such as cough, hoarseness, chest pain, and asthma) respond less reliably to antireflux surgery. Regardless, it is important to note that the diagnosis of GERD cannot be secured with symptoms alone, because patients with typical symptoms do not always have true GERD. Late complications of GERD include stricture of the distal esophagus (peptic stricture) and intestinal metaplasia of the distal esophageal mucosa (Barrett’s esophagus). The concern with Barrett’s esophagus is its predisposition to the development of dysplasia, which can lead to malignant transformation of the distal esophagus. Dysplasia can be either low grade or high grade, based on histologic analysis. Current recommendations for managing patients with Barrett’s esophagus associated with low-grade dysplasia include routine follow-up endoscopy every 6 to 12 months with 4-quadrant biopsies every 1 to 2 cm of involved esophagus. Management of high-grade dysplasia is evolving and can involve anything from endoscopic therapy to esophagectomy. Barrett’s esophagus with high-grade dysplasia should be managed by an esophageal specialist.

Diagnosis

Aggressive workup of GERD is usually reserved for when surgical intervention is being considered, or if late complications are present, such as stricture or Barrett’s esophagus. The workup for GERD should include (1) esophageal pH study, (2) barium swallow, and (3) upper endoscopy. Esophageal manometry is often done to exclude esophageal motility disorders and to tailor the choice of antireflux surgery. Gastric emptying studies can also be obtained in patients with bloating, nausea, or vomiting symptoms to rule out gastric emptying disorders. Appropriate preoperative workup is essential to ensure the best chances for surgical success.

Medical Treatment

Currently, the initial therapies for GERD should include behavioral modifications and the use of PPIs. Behavioral modifications include avoiding eating late at night, sleeping at an incline, and avoiding agents that relax the LES (such as alcohol or peppermint) (Table 12-1). PPIs have been found to successfully control

symptoms in the majority of patients with GERD (>90% success). For patients who fail nonoperative management or desire to avoid the potentially negative side effects of PPIs (decreased bone mineral density, *Clostridium difficile* colitis, kidney issues), surgical intervention is a good option. The development of “less invasive” laparoscopic procedures for GERD has reduced the threshold for surgical intervention.

TABLE 12-1 Behavioral Modifications for Treating GERD

	Modification	LES Competency	Gastric Pressure and Emptying	Mucosal Irritant
Dietary behavior	Eat small meals		+	
Dietary content	Avoid acidic foods			+
	Avoid fatty meals	+	+	
	Avoid caffeine, chocolate	+		
Postural modification	Elevate the head of the bed		+	
	Avoid lying down after meals		+	
Social habits	Avoid smoking	+		+
	Avoid alcohol	+	+	+
Medications	Avoid anticholinergics, calcium, β -blockers, xanthines, and aspirin	+	+	+
Obesity	Lose weight		+	

GERD, gastroesophageal reflux disease; LES, lower esophageal sphincter.

Surgical Treatment

Unlike medications, antireflux surgery addresses the underlying anatomic cause of GERD by augmenting a weak LES and mitigating the reflux of gastric contents up into the esophagus. Predictors of successful response to surgery include (1) a positive pH test, (2) the presence of typical reflux symptoms, and (3) symptomatic relief with PPIs. Although fundoplication may reverse or prevent dysplastic progression of small areas of Barrett’s esophagus in many patients, there is currently no evidence that it prevents the development of esophageal adenocarcinoma. The principles of antireflux surgery include (1) restoration of a 2- to 3-cm intra-abdominal segment of esophagus, (2) closure of the diaphragm, and (3) reinforcement of the LES, usually with a fundoplication. The purpose of the fundoplication wrap is to accentuate or re-create the gastroesophageal flap mechanism (where distension of the stomach fundus leads to external compression of the LES, reinforcing its closure, mimicking the esophageal clasp fibers). Numerous antireflux procedures have been described; they include the Nissen, Belsey, Hill, Dor, and Toupet procedures. These procedures can be categorized into complete or partial stomach wraps and transabdominal versus thoracic surgical approaches (Table 12-2).

TABLE 12-2 Antireflux Procedures

Procedure	Degree of Stomach Wrap	Surgical Approach
Nissen	360	Abdominal or thoracic
Belsey-Mark	240	Thoracic
Toupet	Posterior 270	Abdominal
Dor	Anterior 180	Abdominal
Hill	0 ^a	Abdominal

^aAlthough the Hill procedure does not attempt to wrap the stomach around the distal esophagus, it still follows the key principle of reinforcing the lower esophageal sphincter by accentuating the gastroesophageal flap valve.

Currently, the Nissen fundoplication is the most commonly performed antireflux procedure. It is usually performed through a transabdominal approach and consists of a complete (360°) fundoplication wrap, whereas other funduplications are considered partial wraps (Figure 12-12).

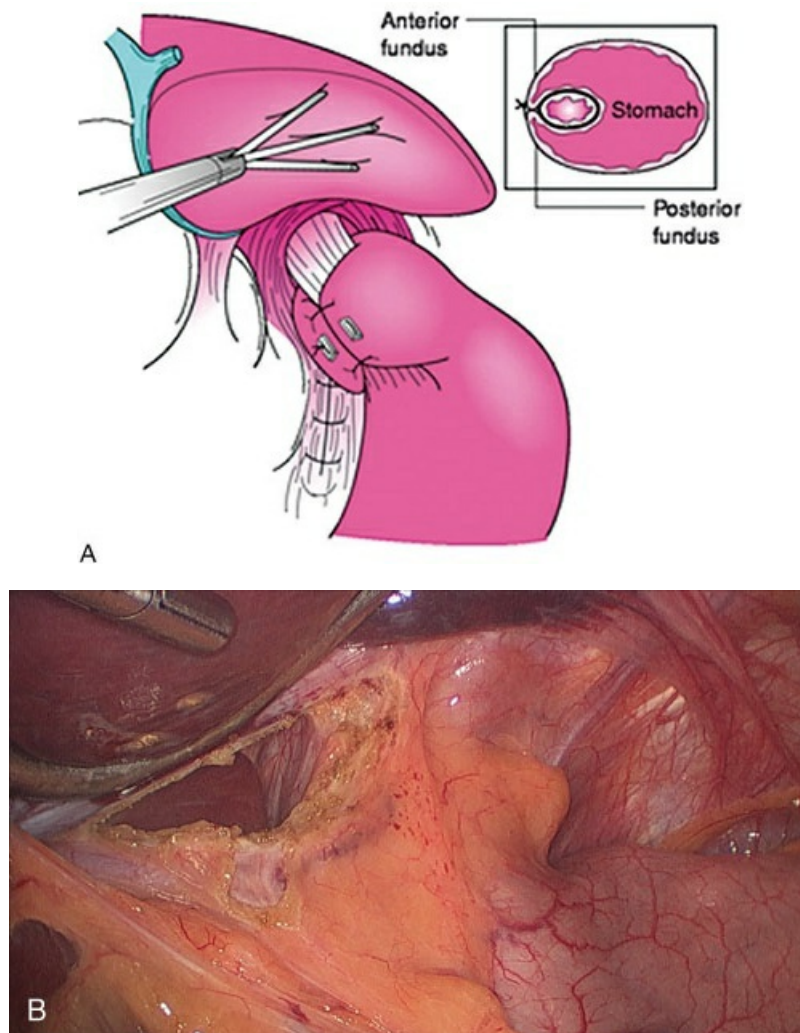

Figure 12-12 A, The Nissen fundoplication procedure is a full 360° wrap. The gastroesophageal flap is re-created where a portion of the fundus overlaps the distal esophagus to provide external compression support of competency for the distal esophagus. B, Endoscopic picture of fundoplication. (A, Reprinted with permission from Mulholland MW, Lillemoe KD, Doherty GM, et al. *Greenfield's Surgery*. 4th ed. Philadelphia, PA:

Lippincott Williams & Wilkins; 2006. B, Reprinted with permission from Luketich JD. *Master Techniques in Surgery: Esophageal Surgery*. 1st ed. Philadelphia, PA: Wolters Kluwer Health; 2014.)

Some surgeons believe there is less postoperative dysphagia and gas bloat after a partial wrap, whereas other surgeons believe there is a lower recurrence rate of GERD after a complete wrap. In the end, if the principles of antireflux surgery are followed (restoration of the intra-abdominal esophageal length, closure of the diaphragmatic defect, and reinforcement of the LES), excellent results have been reported for the various antireflux procedures (success rates of >90%). Mortality should be <1%. Newer antireflux procedures are based on these same principles and differ mainly on the surgical approach (laparoscopic vs. robotic vs. endoscopic) and the type of LES reinforcement employed (magnetic sphincter augmentation devices, radiofrequency ablation, bulking agents, etc.). The Collis gastroplasty procedure (also known as a “wedge fundectomy”) is used in combination with a fundoplication when there is esophageal shortening from chronic severe GERD. In the Collis gastroplasty procedure, a segment of neo-esophagus is created by wedging out a portion of the gastric fundus to create a new tubularized length of stomach, resembling the esophagus (Figure 12-13). This results in the lengthening and creation of a “neo” intra-abdominal esophagus.

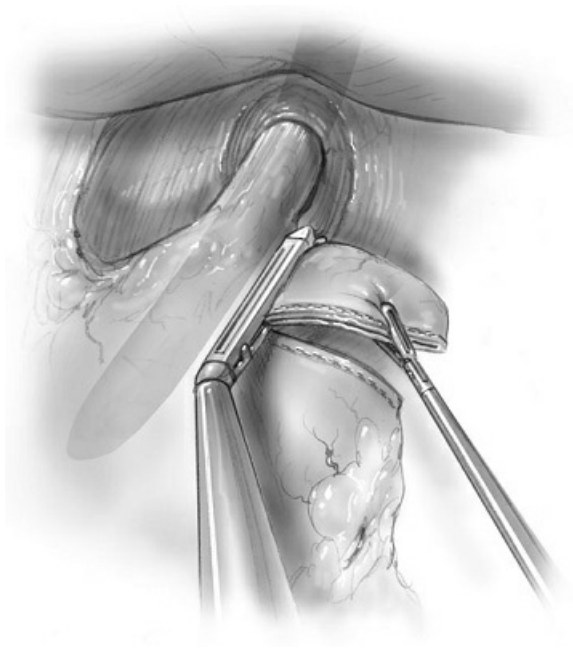

Figure 12-13 When the esophagus is shortened and retracted into the chest from chronic gastroesophageal reflux disease, the Collis gastroplasty procedure is used to re-create a distal “esophageal” tube from the stomach. The shortened esophagus is lengthened 5 cm by stapling the fundus into a tube of “neo” esophagus. (Reprinted with permission from Swanstrom LL, Soper NJ. *Mastery of Endoscopic and Laparoscopic Surgery*. 4th ed. Philadelphia, PA: Wolters Kluwer; 2013.)

Esophageal Carcinoma

Between 1987 and 2007, the incidence and mortality rate for esophageal cancer have remained constant despite significant shifts in histologic type in the United States. Incidence per year has remained around 4 to 5 per 100,000, with mortality rate being similar at 4 to 5 per 100,000. Overall survival for patients diagnosed

with esophageal cancer remains dismal at around 20% for 5 years, mainly because of advanced disease at the time of diagnosis. There are two histologic types of esophageal cancer, squamous cell carcinoma (SCC) and adenocarcinoma. Although both types of esophageal carcinoma carry a poor prognosis and are managed similarly, their etiology, epidemiology, and anatomic characteristics are different enough to warrant distinction between the two.

Until recently, SCC was the most common type of esophageal cancer seen in North America and Europe (recently, adenocarcinoma has surpassed SCC in prevalence). There is a higher incidence of SCC seen in African Americans and males (near 4:1 ratio). SCC is seen mainly in the mid- to proximal segment of the esophagus but can also involve the distal segment. There has been a strong association between alcohol and tobacco consumption with SCC. Other factors believed to increase risk for SCC include a high dietary intake of nitrosamine, dietary deficiencies in vitamins and minerals (including Plummer-Vinson syndrome), genetic predisposition (tylosis), achalasia, and a history of caustic injury to the esophagus.

Adenocarcinoma has surpassed SCC as the most common esophageal cancer type encountered in North America and Europe. Its incidence in the Western world has increased 4-fold over the past two decades. The prevalence of adenocarcinoma is higher in whites than in African Americans. It involves the distal esophagus and is associated with Barrett's esophagus from GERD. Although the association between adenocarcinoma and Barrett's disease is not disputed, the role for PPI and antireflux procedures as a means to slow or reverse Barrett's disease (thereby reducing the risk for developing adenocarcinoma) remains controversial.

Diagnosis

Because of the increased prevalence of adenocarcinoma in the West, the clinical presentation and history for esophageal carcinoma has changed. Both types of esophageal cancer usually present with dysphagia to solid food and weight loss, but with adenocarcinoma, a history of reflux disease is frequently associated. On presentation, the patients with adenocarcinoma are usually healthier, with less advanced disease, especially if they have been undergoing surveillance endoscopy of Barrett's disease. Patients with SCC usually present with more advanced disease, greater weight loss, and a history of smoking and alcohol abuse.

Workup for esophageal cancer is mainly intended to confirm the diagnosis and stage the cancer. Initial diagnostic study is frequently the barium swallow to evaluate the cause of dysphagia. Barium swallow is the first study performed and will typically demonstrate stricture with irregular filling defect (Figure 12-14).



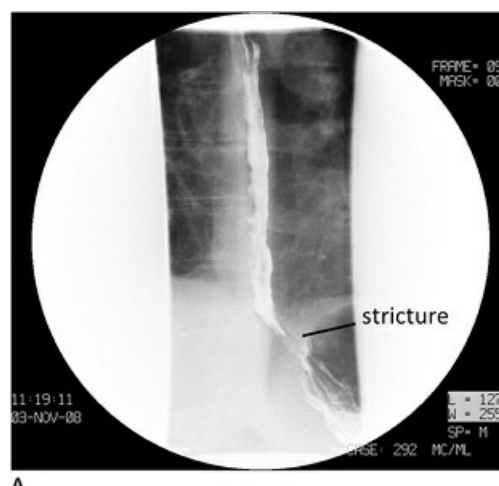

A

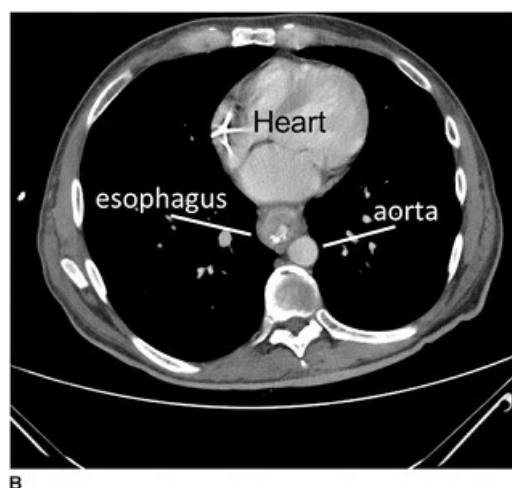

Figure 12-14 A, Barium swallow and B, corresponding computed tomography scan cut demonstrating a distal esophageal cancer.

CT scan can be useful in defining the extent of the tumor and abnormal-appearing lymph nodes. However, CT scan alone is not enough to prove tumor invasion of adjacent structures, because distinction between local inflammatory reaction and tumor invasion is not possible. Endoscopic evaluation is mandatory for histologic confirmation of esophageal cancer. In patients with Barrett's dysplasia, endoscopic surveillance with routine biopsies helps identify early malignant changes. EUS is performed to define the depth of tumor invasion and in assisting with localizing adjacent suspicious lymph nodes for fine-needle aspiration. In tumors involving the proximal and midesophagus, bronchoscopy is performed to rule out tracheobronchial involvement. The combination of CT scan and PET scan is helpful in identifying distant metastasis. Other than lymph nodes, the distant organs most commonly involved with metastatic disease are the liver and the lungs.

Staging

Once diagnostic studies are completed, the esophageal cancer can be staged using the current 2017 TNM staging definitions from the American Joint Committee on Cancer. In the most recent update on esophageal cancer staging, squamous cell and adenocarcinoma are graded differently, with tumor location used only for the staging of squamous cell cancer. Remembering the TNM criteria for each stage is difficult, but a useful guideline to remember is the distinction between early ($\leq$ Stage IIa) from more advanced stages of esophageal cancer. For Stages IIa or earlier, there is limited local tumor invasion and no lymph node involvement, with no metastasis. A more detailed description of early stage esophageal cancer is shown in Table 12-3.

TABLE 12-3 Criteria for Early Stage ($\leq$ IIa) of Esophageal Cancer

	T	N	M	G	Location
Adenocarcinoma stage $\leq$IIa	$\leq$ T2	N0	M0	Any	Not applicable
Squamous cell carcinoma stage $\leq$IIa	T1	N0	M0	Any	Any
	T2–3	N0	M0	G1	Any

T2-3	N0	M0	G2-3	Lower
------	----	----	------	-------

The distinction between early stages (I and IIa) and more advanced stages (IIb and IV) is useful, because current 5-year survival is 50% or greater for the early stages when compared with <30% for advanced stages.

Surgical Treatment

Surgical resection remains the best chance for the cure of esophageal cancer. Despite significant improvements in surgical morbidity and mortality, long-term outcome after attempted curative resection remains poor, with most series reporting an overall 5-year survival rate of 20%. Only in the early stages (contained tumor with no lymph node involvement, or tumors that show complete regression after preoperative chemoradiation) has there been a significant long-term survival of >50%.

Surgical treatment of esophageal carcinoma is based upon the principle of complete local resection of the tumor with reconstruction of the alimentary tract by using another segment of the GI tract. Variations on the procedure depend upon what segment of the GI tract is used for esophageal reconstruction and the surgical approach used for resecting the tumor.

Esophageal Substitutes

Esophageal substitutes that have been used for reconstruction include stomach, colon, and jejunum. Which of these is used depends upon availability, location of the resected esophageal segment, and surgeon preference. Surgeons who have an interest in performing esophagectomies should be familiar with more than one technique, because options may be limited by the clinical history (prior gastrectomy, vascular disease, etc.).

The stomach is the most frequently used conduit in esophagectomies. The advantage of using the stomach includes its rich vascular supply, ease of surgical mobilization as a vascularized pedicle, and the need to create fewer GI anastomoses. When used as a conduit, the left gastric and the short gastric arteries are divided, allowing the fundus to be mobilized into the chest or neck. The stomach is then left with blood flow coming from the right gastric and gastroduodenal arteries. Because the vagus is divided during esophageal resection, a pyloromyotomy is often performed to facilitate gastric emptying. The drawbacks of using the stomach as a conduit include the risk of ischemia in the fundus because of dependent collateral flow and postoperative gastroesophageal reflux symptoms after destruction of the LES mechanisms. Reflux appears to be more common when an intrathoracic gastroesophageal anastomosis is used, when compared with a cervical anastomosis.

The left colon can also be used as an esophageal substitute, and it is the next most frequently used after the stomach. Some surgeons prefer using the left colon to the stomach because of its longer available length, favorable vascular anatomy, and close size match with the esophagus. The left colon is used in an isoperistaltic fashion, with a vascular pedicle dependent upon the left colic artery branch of the inferior mesenteric artery. When compared with the stomach, the colon has the advantage of a longer and more relaxed reach to the cervical esophagus. The colon is also more resistant to acid reflux. The disadvantages of using the colon include the need to perform two additional anastomoses and the greater technical experience needed in assessing and mobilizing the colon vasculature. Preoperative colonoscopy and visceral angiography is required to verify the absence of pathology and adequate blood supply to the colon.

There are two ways of routing the colon interposition graft. The preferred route is through the resected

esophageal space in the posterior mediastinum. An alternate route is through the retrosternum, which is used if the posterior mediastinal space is not available because of extensive disease or scarring, or if the diseased esophagus cannot be safely removed. The retrosternal route is not optimal because of a more circuitous route, increasing the risk of obstruction because of kinking of the conduit, especially at the thoracic inlet.

The jejunum is rarely used as an esophageal substitute. It is occasionally used as a free graft, especially when a short segment of the cervical esophagus is resected. The jejunal free graft is placed as an interposition graft between the esophageal ends, with its vascular supply reconstructed through microvascular anastomosis of the jejunal vessels to the neck vessels. A pedicled jejunal graft for extensive esophageal reconstruction is difficult to create because of its unfavorable vascular anatomy. Jejunal reconstruction via a Roux-en-Y connection (see chapter 13 “Stomach and Duodenum” for description) can be used when total gastrectomy is combined with distal esophagectomy.

Surgical Procedures

Surgical resection of the esophagus can be performed by either a thoracotomy or a transhiatal approach. Both frequently require a concomitant incision through either an abdominal incision or a cervical incision, or both. Each technique has its proponents, claiming advantages in operative mortality, postoperative morbidity, and cancer survival. The thoracotomy approach for esophageal resection has been the historical standard, with proponents claiming a cleaner and visually direct resection of the tumor. However, because a thoracotomy is often associated with a higher morbidity than an abdominal incision, the transhiatal approach was introduced. This approach, which avoids a thoracotomy, may provide significant advantages in certain clinical scenarios, such as in some patients with poor pulmonary function, or those who have had previous major thoracic procedures. A transhiatal esophagectomy is performed via a cervical and abdominal incision, with the esophagus and the tumor removed partly by blunt, blind hand dissection. The main advantage of this technique is avoidance of a thoracotomy incision. The argument against transhiatal esophagectomy is the risk of limited access to uncontrolled bleeding and the limited resection of large tumors involving the surrounding esophageal tissue. Although there have been multiple retrospective studies supporting either the thoracotomy or transhiatal surgical approach (with respect to cancer survival and perioperative complications), the surgeon should be familiar with both surgical techniques. Tumor location, clinical history, or patient functional status may enhance the theoretical advantages of one approach over the other.

Three main surgical approaches have been described in performing a thoracotomy. The most common approach is via the right thorax combined with an abdominal incision (Ivor Lewis). In an Ivor Lewis approach, the gastroesophageal anastomosis is located in the right chest (Figure 12-15). For tumors involving the proximal and midesophagus, a three-incision (abdominal, right thoracotomy, and cervical) approach has been described (McKeown). The McKeown procedure is similar to the Ivor Lewis approach, other than the addition of the third cervical incision and a cervical gastroesophageal anastomosis. The potential advantages of the McKeown procedure include wider surgical margins due to more extensive proximal resection of the esophagus and construction of a cervical anastomosis, where the consequences of a possible anastomotic leak are less severe than an intrathoracic anastomotic leak. For a distal esophageal tumor extending into the stomach with extensive local disease, a left thoracoabdominal incision has been advocated by some, through which an extensive “en-bloc” resection can be performed with the theoretical benefit of a cleaner oncologic

resection.

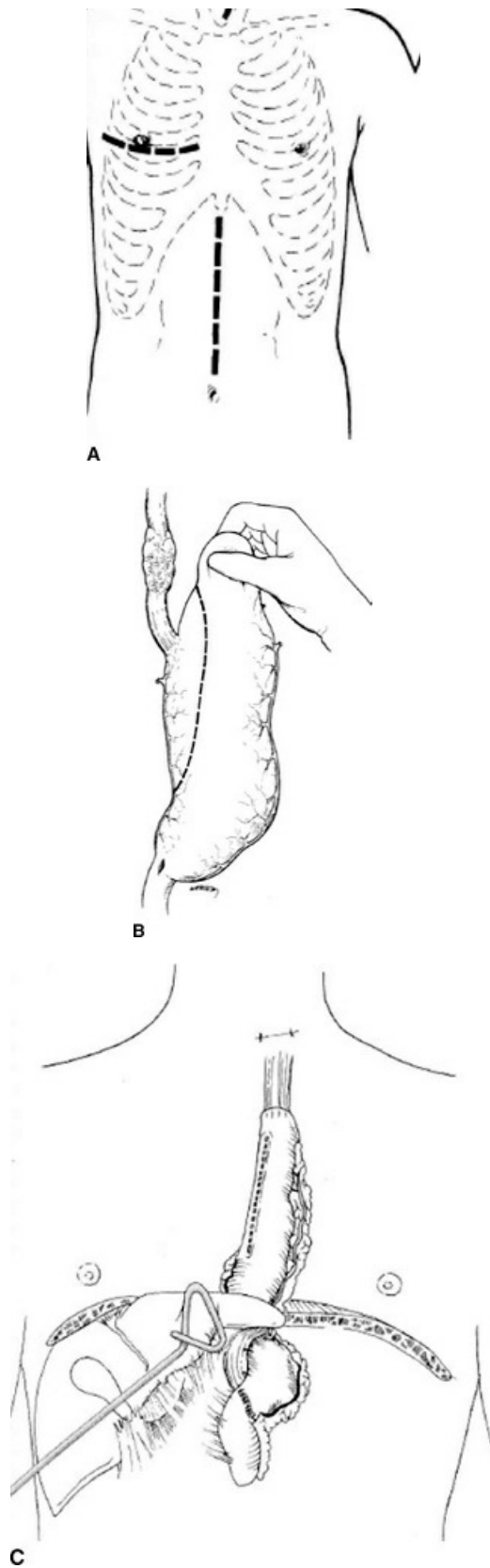

Figure 12-15 A, In the Ivor Lewis approach for esophageal resection, two separate incisions are made. B, The initial abdominal incision is used to mobilize the esophageal replacement conduit (usually the stomach) into

the right chest. C, A second incision is made into the right chest, to complete the resection of the distal esophagus and to reestablish gastrointestinal continuity by anastomosing the stomach to the proximal esophagus. (Reprinted with permission from Kaiser LR, Kron IL, Spray TL. *Mastery of Cardiothoracic Surgery*. 2nd ed. Philadelphia, PA: Lippincott Williams & Wilkins; 2007:145, 143, 161, with permission.)

To avoid the morbidity of performing a thoracotomy, a transhiatal approach for esophageal resection has been proposed. The operation consists of two incisions: an abdominal incision and a cervical incision. The stomach and lower esophagus are mobilized via the abdomen, and a cervical incision is used to mobilize the upper esophagus. Part of the removal of the midesophagus is performed by a blunt, blind hand dissection (Figure 12-16). The fundus of the stomach is mobilized to the neck for a cervical anastomosis. Arguments for a transhiatal approach include avoidance of a painful thoracotomy incision, reduced lung trauma from mechanical retraction, and avoidance of an intrathoracic anastomosis. Concerns with using the transhiatal approach include a limited resection of large tumors (especially those involving the midesophagus), greater potential for local tumor spillage from blunt dissection, and the greater stretch of the stomach to reach the neck. The extra distance required for the stomach to reach the neck can contribute to an increased risk for anastomotic failure because of tension and ischemia. The transhiatal approach seems to be ideally suited for local limited disease involving the distal esophagus, as commonly seen with malignant transformation of Barrett's disease.

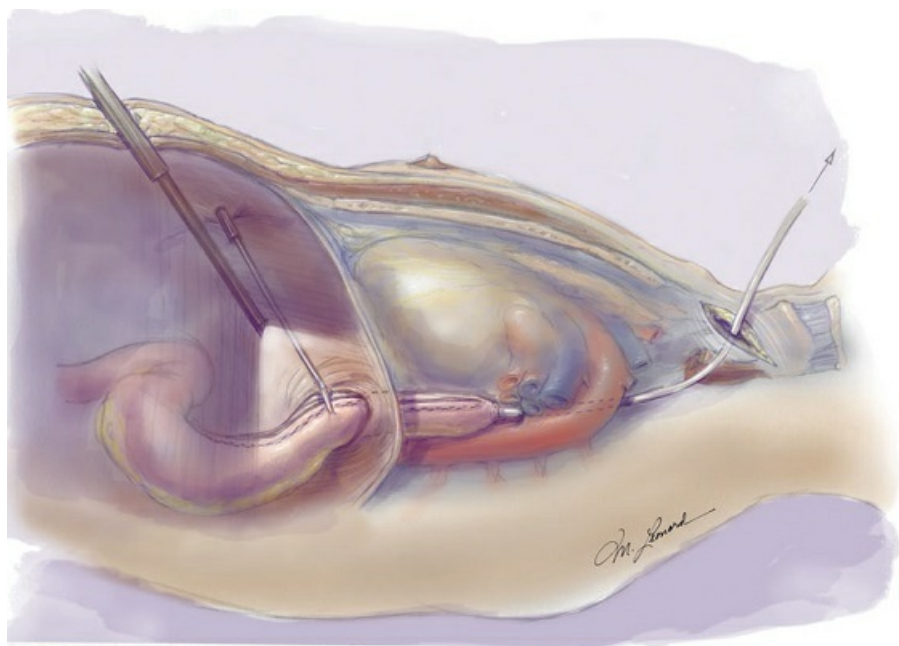

Figure 12-16 As the chest tube is withdrawn through the cervicotomy, the attached gastric conduit is carefully followed laparoscopically to make sure it does not twist, tear, or suffer undue tension. (Reprinted with permission from Swanström LL, Soper NJS. *Mastery of Endoscopic and Laparoscopic Surgery*. 4th ed. Philadelphia, PA: Lippincott Williams & Wilkins, A Wolters Kluwer business; 2014.)

Again, it should be emphasized that despite strong proponents for each of the above-mentioned approaches, there is no definitive study demonstrating a clear advantage of one technique over the other. Understanding of the theoretical benefit and drawbacks of each technique, and the familiarity of using more

than one surgical approach, would allow the surgeon to map a treatment course best serving the individual patient.

More recently, the advent of laparoscopic techniques for esophageal resection has started to provide an alternate approach to patients with resectable esophageal cancer. The laparoscopic equivalent of the thoracotomy and transhiatal esophagectomies has been described with similar long-term cancer survival outcomes, but with reduced surgical morbidity due to less invasive incisions. There is a long learning curve, and currently only limited centers have the expertise to perform successful laparoscopic esophagectomy. As more surgeons gain expertise in minimally invasive techniques, especially robotics, the operative morbidity for esophageal cancer will decline.

Neoadjuvant Therapy

Because of the dismal prognosis in advanced esophageal cancer, the role for neoadjuvant (preoperative) therapy has been intensively pursued. Because most esophageal cancer presents at an advanced stage, the goal of neoadjuvant therapy is to “downstage” the tumor and improve cancer survival after surgical resection. Multiple prospective randomized trials have been conducted, with many studies showing improved cancer survival with neoadjuvant chemoradiation and surgery, as opposed to surgery alone. Most neoadjuvant chemoradiation therapy protocols include a course of 5-fluorouracil and cisplatin with 45 Gy radiation over 6 to 7 weeks, followed by surgical resection a month after completion of treatment. Not all studies demonstrated improved survival, and the cost of increased perioperative mortality and morbidity must be weighed in. The greatest survival benefit occurs in the patient who demonstrates a complete response to neoadjuvant therapy (with no residual tumor found in the resected specimen).

In summary, the use of neoadjuvant chemotherapy remains controversial, and its use is dependent on the institution or physician. The benefit of some survival improvement with neoadjuvant therapy must be balanced against the treatment cost, the increased perioperative morbidity, and the delay in surgical intervention to complete chemoradiation therapy.

Palliative Management

Palliative interventions for patients with terminal esophageal carcinoma are directed toward the relief of severe dysphagia and obstruction. With advances in endoscopic approaches such as stents, laser coagulation, and phototherapy, surgical intervention is rarely indicated for palliation. Chemoradiation remains an effective means of palliation, and its effect is more durable. However, the benefit of palliative chemoradiation does not occur immediately and takes several weeks before the patient sees any improvement. Most endoscopic palliative interventions can provide immediate relief, but there is a higher risk of complications because of perforation, and their effects may not be long-lasting.

Dilatation

Immediate improvement of dysphagia can be obtained using dilators or balloon expansion. These techniques of dilatation are relatively simple and readily available in most hospitals, but their effect is usually of short duration. The main risk is that of perforation.

Stents

Endoscopically placed expandable metal stents have replaced plastic, rigid tubes for treating obstructing lesions. They can provide immediate relief but require expertise in sizing and placement. Recurrence of obstructive symptoms can occur within a few months, requiring reintervention. Complications include stent migration, food impaction, and perforation. Stents are used for mid- and distal esophageal tumors and can be associated with significant reflux when placed in the distal esophagus.

Laser and Photodynamic Therapy

Endoscopically guided laser “coring” of obstructing tumors can be effective but carries a high risk of perforation. Photodynamic therapy consists of using photosensitizing agents followed by local light therapy to ablate the tumor. Because of the limited depth of penetration by the laser light, the risk of perforation is reduced, but the extent of tumor debulking is, therefore, limited.

Radiation and Chemoradiation

Chemoradiation therapy can be very effective and durable in reducing tumor mass and improving dysphagia. Compared with the other palliative modalities, there is less limitation from tumor location and size or the availability of endoscopic expertise. The limiting factor of chemoradiation is the lag period of weeks to achieve effect and systemic debilitation from chemotherapy.

Ideally, centers treating patients with advanced esophageal cancer should have expertise in multiple options of palliation, because it is likely that the patients will need more than one approach for their disease. Ultimately, the goal of palliation is to provide a “comfortable” quality of life in the limited time available for the patient. Any aggressive palliative intervention must be weighed against potential for major complications and the need for acute hospitalization.

ESOPHAGEAL PERFORATION

Traumatic injury to the esophagus is a frequently encountered surgical emergency seen in thoracic surgery. It is useful to separate injury occurring at the cervical esophagus from that occurring at the thoracic esophagus. The etiology, prognosis, and management differ, depending on the location of the perforation.

Cervical Esophageal Injury

The majority of cervical esophagus injuries are caused by endoscopic instrumentation, especially at the level of the cricopharyngeal sphincter. Penetrating trauma to the neck is another common cause of cervical esophageal injury, because it is more vulnerable because of its location when compared with the thoracic esophagus. The immediate concern of cervical esophageal injury is sepsis. The ability for infection from a cervical esophageal injury to rapidly extend into the posterior mediastinum (posterior descending mediastinitis) is a classically described entity. The retrovisceral space is located posterior to the esophagus and anterior to the prevertebral fascia. This space connects the paracervical esophageal space to the posterior mediastinum, providing a route for infection to rapidly descend from the neck into the mediastinum (Figure 12-17).

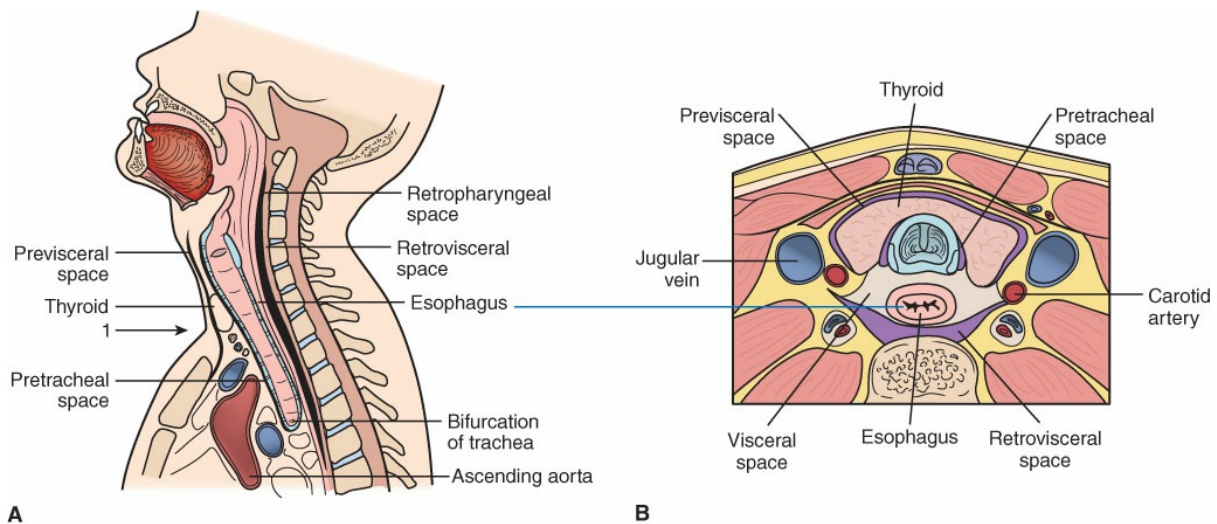

Figure 12-17 The retropharyngeal space and the retrovisceral space are a plane of loose connective tissue running behind the pharynx and esophagus, anterior to the vertebral bodies. This tissue plane is a potential space connecting the posterior pharynx and esophagus down into the posterior mediastinum (A). Because it consists of loose connective tissue, infections arising from the pharynx or cervical esophagus can travel quickly down into the posterior mediastinum (posterior descending mediastinitis). The numeral (1) represents the level of cross-sectional view illustrated in (B).

Initial symptoms of cervical esophageal injury include pain with swallowing and neck flexion. Tenderness and crepitus may be present. On plain x-ray films, air may be seen in the retrovisceral space, possibly extending down to create pneumomediastinum. Indication for surgical intervention in suspected cervical esophageal injury can be based on history, clinical exam, and simple x-rays. A positive barium esophagram study is not mandatory, because up to 20% of these studies may be negative.

The treatment of cervical esophageal injury consists of intravenous antibiotics, surgical debridement, and drainage. Surgical approach is through a cervical incision on the side of injury. Drainage and debridement of the retrovisceral space is performed, extending down to the superior posterior mediastinum if infection extends downward. A gastrostomy tube is placed if a prolonged period of limited oral intake is anticipated. Primary repair of the esophageal injury is attempted, but not required because most cervical esophageal injuries will heal with adequate drainage, restricted oral intake, and the absence of distal esophageal obstruction. If there is an associated tracheal injury, a pedicled muscle flap is incorporated into the procedure to prevent tracheoesophageal fistula formation.

Thoracic Esophageal Injury

Thoracic esophageal perforation is most commonly caused by the instrumentation of a diseased esophagus, usually after attempted dilatation of a distal esophageal obstruction such as a peptic stricture. Spontaneous rupture of the distal esophagus can occur, though, after violent retching and emesis (Boerhaave's syndrome). Major perforation of the thoracic esophagus usually presents with acute signs of sepsis, and it is commonly associated with chest pain, respiratory distress, and pleural effusion. A recent history of esophageal instrumentation or violent emesis, associated with an acute onset of clinical distress, should lead to a suspicion

of esophageal perforation. Historically, patients with a Boerhaave's tear present in a more clinically dramatic fashion and have a worse prognosis because of greater contamination from spillage of esophageal and gastric contents into the chest cavity. It should be noted that, similar to Boerhaave's syndrome, a Mallory-Weiss tear is a gastroesophageal junction tear that also occurs after forceful vomiting. However, Mallory-Weiss tears are nontransmural and primarily cause upper GI bleeding.

Workup of suspected thoracic esophageal perforation starts with plain x-rays, which may demonstrate pneumomediastinum and pleural effusion. An upper GI swallow or CT scan with an on-table swallow of contrast is helpful in determining the extent of injury and infection. Assessment for the presence of concomitant esophageal disease is needed to help determine optimal surgical management.

Treatment options include expectant medical management or surgical intervention. There has been much debate about nonoperative management with antibiotics, nasogastric drainage, and distal tube feeds or parental nutrition. However, nonoperative management should be the exception, and not the rule, as specific criteria need to be met for the medical management of esophageal perforation. They include a limited perforation contained within the neck or mediastinum and a clinically stable patient. Surgical principles for managing esophageal perforation include good debridement of infected tissues, two-layer repair of the mucosa and muscularis layers, and reinforcement (often using a pedicled intercostal muscle flap). Any concomitant esophageal disease needs to be identified and addressed, because a residual obstruction or pathology can place tension on the surgical repair. This includes concomitant myotomy for achalasia, dilatation of fibrotic strictures, and in some cases, esophagectomy for obstructing esophageal carcinoma. In the presence of terminal esophageal cancer, T-tube drainage via the perforation or intraluminal stenting may be alternatives to consider. Surgical esophageal exclusion has been used in managing significant esophageal injury when the patient is too ill to tolerate an extended surgical procedure for repair. Esophageal exclusion is achieved by stapling off the injured segment, cervical drainage by a spit fistula (cervical esophagostomy), feeding jejunostomy tube, wide drainage, and local debridement. Spontaneous recanalization across the staple line can occur, or reconstruction with a gastric, colonic, or jejunal conduit can be offered after recovery.

HIATAL HERNIAS

There are four types of hiatal hernias described. The most common type is the sliding hiatal hernia (type I), which is frequently associated with GERD. In type I, the gastroesophageal junction slides in and out of the chest through the esophageal hiatus. In the other three types of hiatal hernias, there is a component of prolapse of the stomach or other abdominal organs into the chest.

In a type II (true paraesophageal) hernia, there is isolated stomach prolapsed through a weakened phrenoesophageal ligament, but with preservation of the gastroesophageal junction in the abdomen. A type III hernia is a combination of sliding and paraesophageal hernia, and type IV involves herniation of other organs such as the colon or spleen (Figure 12-18).

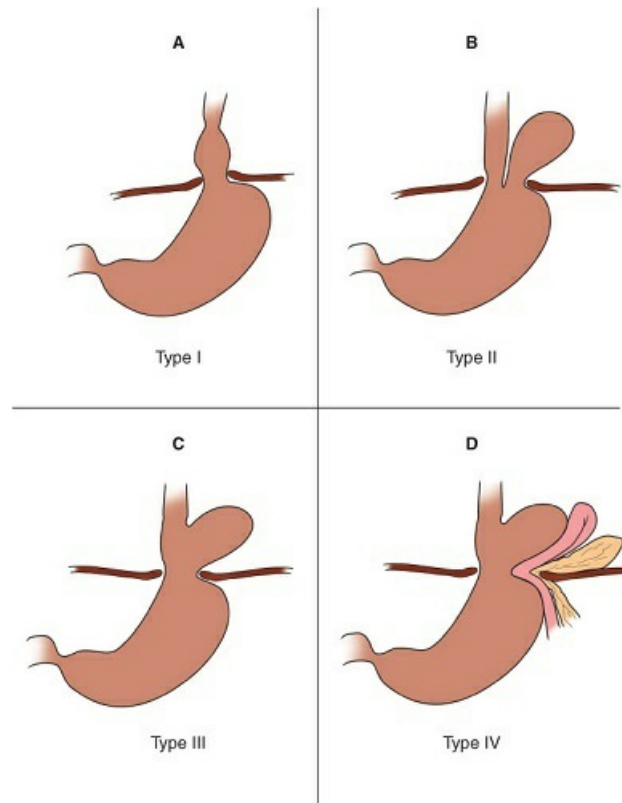

Figure 12-18 Type I and type II hiatal hernias. A, In type I (often associated with gastroesophageal reflux disease), the gastroesophageal junction and proximal stomach slide into the chest because of weakening of the esophageal hiatus. B, In type II, the gastroesophageal junction remains anchored in the abdomen, and a weakening in the phrenoesophageal ligament allows the stomach. C, In type III, the gastroesophageal junction and the stomach migrate into the chest. This is the most common paraesophageal hernia (not counting type I). D, Type IV is type III with other intra-abdominal viscera in the chest. (Reprinted with permission from Luketich JD. *Master Techniques in Surgery: Esophageal Surgery*. 1st ed. Philadelphia, PA: Wolters Kluwer Health; 2014.)

Plain chest radiography can demonstrate the presence of an air-fluid level in the mediastinum or left chest consistent with herniation of the stomach. Contrast upper GI is considered the gold standard for identifying the presence of hiatal hernias. CT scan can provide further details on the anatomy of the hernia, but is usually unnecessary.

Asymptomatic type I hiatal hernias can be observed, because there is no risk for incarceration. Surgical intervention for type I hernia is usually done for symptoms of gastroesophageal reflux, and operative approaches are similar to the ones described in the section on GERD.

Management of asymptomatic type II hernias is controversial. Because of the potential for acute strangulation and ischemia, some physicians believe that elective repair should be recommended for asymptomatic paraesophageal hernias. However, the incidence of acute incarceration and infarction is considered rare, and close observation with patient education seems a reasonable alternative to prophylactic surgery.

Surgical repair of any type of hiatal hernia is typically indicated when symptoms (postprandial pain,

dysphagia, GERD, dyspnea, etc.) are present. Key operative steps include complete reduction of the hernia sac, mobilization of the thoracic esophagus to achieve 2 to 3 cm of intra-abdominal esophageal length, tension-free closure of the diaphragmatic defect (with or without an absorbable mesh), and fundoplication (Figure 12-19).

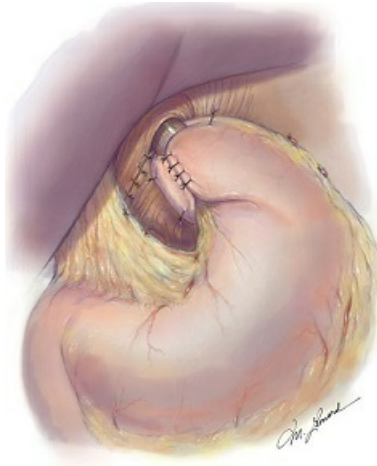

Figure 12-19 A fundoplication anchored to the diaphragm and crura. (Reprinted with permission from Swanstrom LL, Soper NJ. *Mastery of Endoscopic and Laparoscopic Surgery*. 4th ed. Philadelphia, PA: Wolters Kluwer; 2013.)

In chronically debilitated elderly patients who are not candidates for a lengthy surgery, simple laparoscopic hernia reduction with gastropexy (either with sutures or a percutaneous gastrostomy tube) is often satisfactory to alleviate symptoms associated with large paraesophageal hernias.

ESOPHAGEAL MOTILITY DISORDERS

Achalasia

One of the most notorious motility disorders affecting the esophagus is achalasia, which translates as “failure to relax.” The primary abnormality is believed to be a degenerative disease of the myenteric (Auerbach’s) neural plexus. This leads to denervation of the esophagus with resultant failure of relaxation of the LES upon swallowing and absent esophageal peristalsis. The primary complaint in patients with achalasia is progressive dysphagia to solids and then liquids. Because patients commonly complain of regurgitation symptoms, they are often initially misdiagnosed as having GERD.

Achalasia is often diagnosed on a barium swallow study, which shows a classic “bird’s beak sign” where contrast meets a gradually tapering obstruction at the LES, resembling a bird’s beak (Figure 12-20). On manometric studies, there is failure of the LES to relax with swallowing, combined with the absence of normal peristaltic contractions of the esophagus. Endoscopy is always performed to rule out other possible causes of chronic distal obstruction, which can also lead to proximal esophageal dilatation, such as carcinoma (pseudoachalasia).

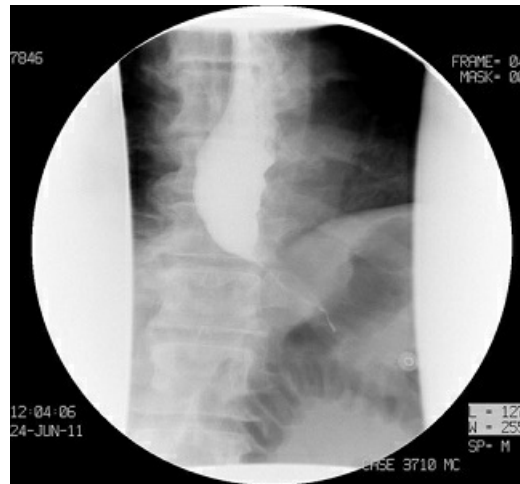

Figure 12-20 Classic bird's beak appearance of achalasia seen during barium swallow because of proximal esophageal dilatation associated with failure of the distal esophageal sphincter to relax.

Treatment of achalasia is limited to palliative interventions, because the disease cannot be cured. Interventions are directed to relieving LES spasm through medical management, endoscopic intervention, or surgical myotomy. Initial approach sometimes includes the use of oral/sublingual nitrates and calcium channel blockers to promote LES relaxation prior to meals, but unfortunately medications almost never give patients any durable relief of symptoms. Therefore, the current mainstays of treatment for achalasia are endoscopic balloon dilatation of the LES and surgical myotomy. Endoscopic pneumatic balloon dilation is the most effective nonsurgical intervention available to achalasia patients. Dilations can last anywhere from a few months to a few years, but repeated dilations are often necessary. Because of the cumulative risk of perforation with repeated dilations, surgical myotomy is often preferentially performed in younger patients. Endoscopic injection of the LES with botulinum toxin has also been used, but with limited success.

Surgical myotomy (called Heller myotomy) can be performed through a transthoracic or transabdominal incision (Figure 12-21). Studies have been done to demonstrate the advantage of one approach over the other, but ultimately, surgeon preference and clinical history are major determinants of surgical technique. Currently, a laparoscopic approach for the myotomy provides better patient comfort and the advantage of better visualization of the myotomy, possibly improving long-term outcomes (Figure 12-22). Many surgeons emphasize the importance of extending the myotomy toward the stomach for at least 2 to 3 cm. Fundoplication is performed concomitantly to prevent gastroesophageal reflux after making the LES incompetent.

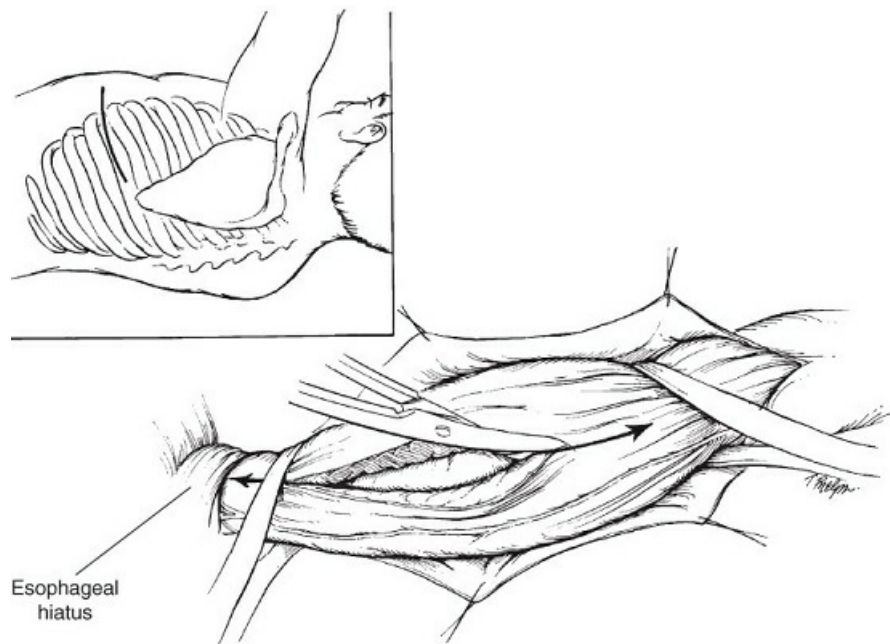

Figure 12-21 Heller myotomy for the treatment of achalasia, in which the distal esophageal sphincter is divided down to the mucosa. Some surgeons combine a fundoplication procedure to minimize reflux, although there is some controversy with a risk for causing residual distal obstruction. (Reprinted with permission from Kaiser LR, Kron IL, Spray TL. *Mastery of Cardiothoracic Surgery*. 2nd ed. Philadelphia, PA: Lippincott Williams & Wilkins; 2007:166.)

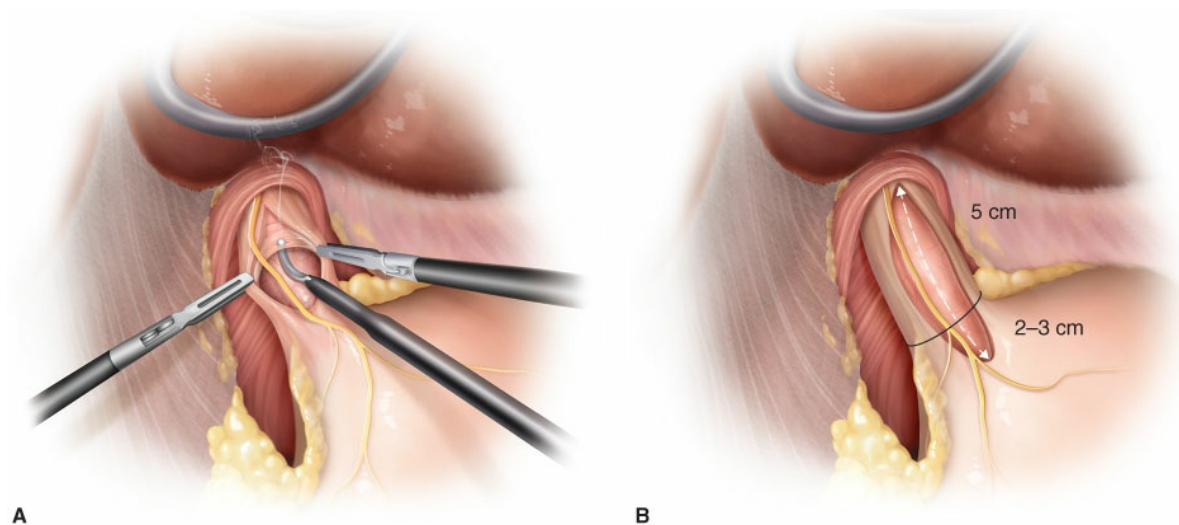

Figure 12-22 Heller myotomy. **A**, Circular fibers incised with cautery after splitting the longitudinal fibers laparoscopically. Mucosal preservation is key. **B**, Emphasis on a 5-cm myotomy with 2 to 3 cm on the stomach side to prevent inadequate myotomy. (Reprinted with permission from Luketich JD. *Master Techniques in Surgery: Esophageal Surgery*. 1st ed. Philadelphia, PA: Wolters Kluwer Health; 2014.)

Endoscopic surgical therapy is now available for achalasia. POEM involves endoscopically creating a submucosal tunnel and then performing a myotomy of the LES. Reflux rates after this procedure can be high, as a fundoplication is not performed concomitantly.

Major and Minor Disorders of Peristalsis

Major and minor disorders of esophageal peristalsis include such disorders as ineffective esophageal motility (IEM), distal esophageal spasm, and hypercontractile (jackhammer) esophagus. IEM is often asymptomatic but can manifest as dysphagia. There is no known treatment for this disorder, but esophageal prokinetic medications have been tried with some success. Spastic esophageal disorders (such as distal esophageal spasm and jackhammer esophagus) usually present as dysphagia and noncardiac chest pain. Management is typically limited to medical treatment with nitrates and calcium channel blockers, but long myotomy has also been described to have good symptomatic improvement.

Esophageal Diverticula

An esophageal diverticulum is an outpouching from the wall and is classified as either a pulsion or a traction diverticulum. Pulsion diverticula are more common and are almost always associated with esophageal motility dysfunction. They are usually located in the proximal or distal esophagus. Because they lack a full muscle layer, pulsion diverticula are considered to be false diverticula. Traction diverticula are usually located in the midesophagus and often develop from a local lymph node inflammatory reaction causing traction on the esophageal wall. Interestingly, they are almost always associated with esophageal dysmotility as well. Traction diverticula are true diverticula in that all layers of the esophageal wall are involved.

Zenker's Diverticula

Zenker's diverticula are classified as pulsion diverticula and occur in the cervical esophagus. They are caused by uncoordinated or impaired relaxation of the cricopharyngeus muscle on swallowing, causing obstruction and subsequent proximal outpouching of the mucosa and submucosa. Anatomically, they occur posteriorly, in the transition area of weakness between the hypopharynx and the esophagus, just above the cricopharyngeus muscle. Patients are typically elderly and may have some swallowing disorders associated with previous transient ischemic attacks or strokes. Patients with symptomatic Zenker's have regurgitation of recently swallowed food or pills, dysphagia, choking, or halitosis. Diagnosis is confirmed by barium swallow (Figure 12-23).



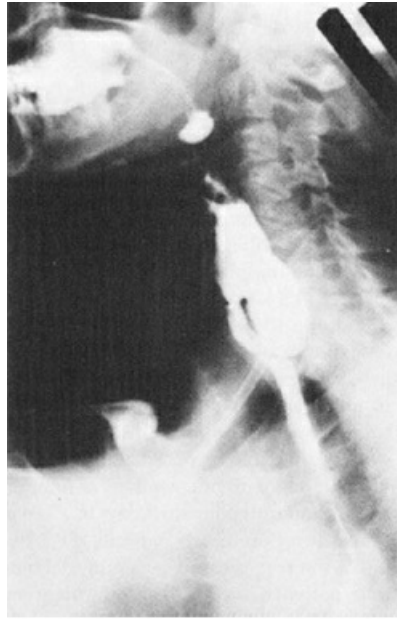

A



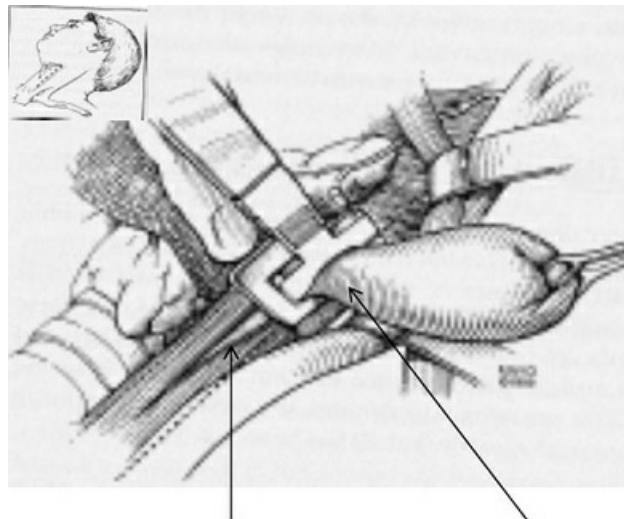

**Cricopharyngeal
myotomy**

Diverticulectomy

B

Figure 12-23 **A**, Barium swallow shows a Zenker's diverticulum. **B**, Surgical treatment consists of a cricopharyngeal myotomy to relieve obstruction and usually a diverticulectomy. (Reprinted with permission from Shields TW, Lociciero J, Reed CE, Feins RH. *General Thoracic Surgery*. 7th ed. Philadelphia, PA: Lippincott Williams & Wilkins; 2009:1963–1965.)

Endoscopy is not necessary for diagnosis but, if performed, should be done with caution, because perforation can occur. Patients with symptoms are treated with cricopharyngeal myotomy and diverticulectomy or diverticulopexy (inversion and fixation of the diverticulum to promote drainage by gravity). Newer endoscopic approaches have been described where the cricopharyngeus muscle is divided with an endoscopic stapler or electrocautery, creating an esophagodiverticulostomy.

Epiphrenic Diverticula

Epiphrenic diverticula occur in the distal third of the esophagus and are generally pulsion diverticula associated with dysfunction of the LES. Epiphrenic diverticula can be caused from complications of GERD such as stricture. Symptoms of these diverticula are similar to other esophageal diverticula, including dysphagia, regurgitation of undigested food, and occult aspiration. When symptomatic, they are referred for surgical intervention. Workup includes barium swallow and manometric studies to identify esophageal dysmotility. A surgical approach for epiphrenic diverticula is usually through a left thoracotomy, with diverticulum resection and repair, followed by stricture dilatation or an extensive distal myectomy to prevent recurrence.

Midesophageal Diverticula

Midesophageal diverticula are commonly associated with inflamed paratracheal lymph node disease associated with tuberculosis, histoplasmosis, or lung cancer, and are usually true diverticula. Pulsion diverticula can also occur in the midesophagus and are associated with esophageal dysmotility, such as distal esophageal spasm or achalasia. Usually, they are asymptomatic and are left alone. Fistula formation to the trachea or adjacent blood vessels can occur, which will lead to respiratory and bleeding symptoms. Surgical treatment consists of excision of the diverticula and repair of the adjacent structure. Frequently, an interposition flap of tissue is used to prevent recurrence and promote healing.

BENIGN ESOPHAGEAL LESIONS

Benign esophageal lesions are uncommon and are categorized by location in the esophageal wall. They are usually asymptomatic and discovered incidentally, although some can present with dysphagia. The most common benign neoplasm is the leiomyoma, which is located in the muscularis layer. Overlying mucosa is almost always uninvolved. The second most common benign mass is an esophageal cyst, which is located in the outermost adventitial layer, partially involving the muscularis layer. The granular cell tumor and fibrovascular polyp are the most common mucosal/submucosal lesions. Most of these lesions occur in the mid-to distal esophagus and commonly present with dysphagia. Barium swallow demonstrates a smooth well-defined mass occupying the lumen of the esophagus. Diagnostic workup includes direct endoscopic visualization and EUS (Figure 12-24).



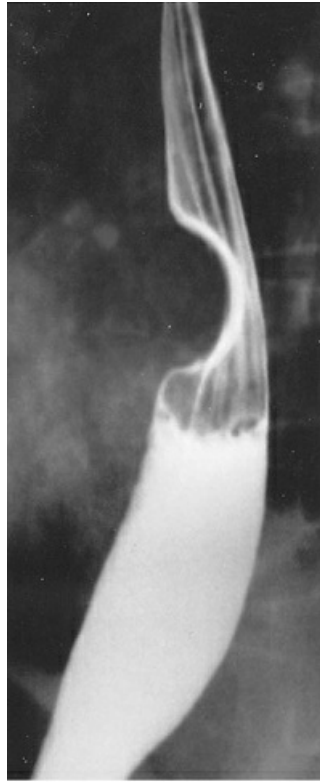

A



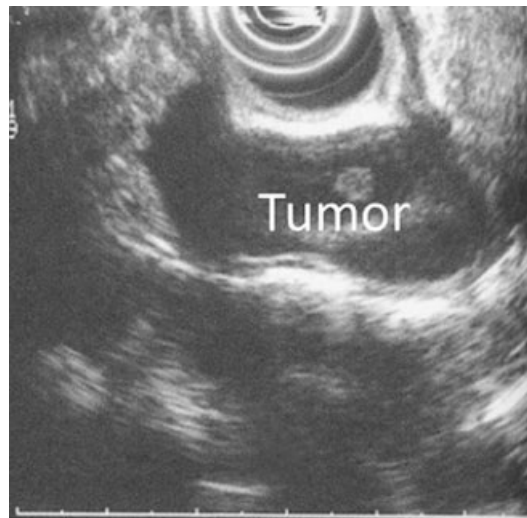

B



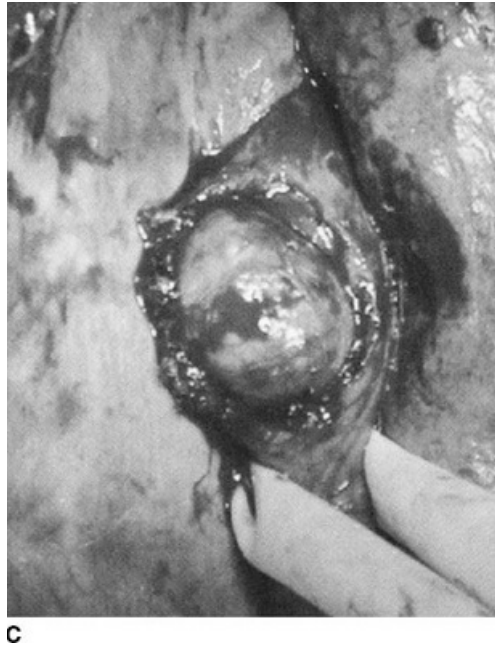

Figure 12-24 Typical appearance of an intramural leiomyoma on (A) barium swallow and (B) endoscopic ultrasound. If surgery is pursued, the leiomyoma is removed by (C) enucleation. (A, Reprinted from Orringer MB, Tumors of the esophagus. In: Sabiston DC Jr, ed. *Textbook of Surgery*. 13th ed. Philadelphia, PA: WB Saunders; 1986:736, with permission. B and C, Reprinted from Shields TW, Locicero J, Reed CE, Feins RH. *General Thoracic Surgery*. 7th ed. Philadelphia, PA: Lippincott Williams & Wilkins; 2009:1978, 1980, with permission.)

In general, small asymptomatic masses can be observed, because there is minimal risk for malignant transformation of these lesions. These lesions can be serially monitored using EUS. Fine-needle aspiration or biopsies should be avoided, because these rarely provide adequate differentiation between a benign leiomyoma and a malignant leiomyosarcoma. Additionally, invasive manipulation of a cyst can result in iatrogenic infection requiring immediate surgical resection. When symptomatic, leiomyomas can be surgically removed by enucleation of the lesion with reapproximation of the muscle layer. Resection can be approached via standard thoracotomy, video-assisted thoracoscopic approach, or endoscopic approach (for smaller lesions). As expected, prognosis is excellent with good results and almost no recurrence.

FOREIGN BODY INGESTION

Foreign body ingestion is most common in toddlers and mentally ill adults. In this patient population, the history must be confirmed with appropriate imaging studies. In adults, most foreign body ingestion is caused by food impaction (poorly chewed meat or bones). The majority of impaction occurs at the level of the cricopharyngeus muscle or at the level of a peptic stricture in the distal esophagus. Symptoms typically include inability to swallow secretions, drooling, and chest pain. Available imaging modalities include plain x-rays of the neck and chest, including lateral views of the neck to rule out cervical or mediastinal emphysema. Barium study is contraindicated because there is a high risk for aspiration, and contrast delineation does not add to management of these patients. CT scan of the neck and chest can provide useful additional information.

Underlying esophageal disease should be considered (e.g., foreign body lodged on an acid-induced stricture), especially if impaction occurs in the distal esophagus.

Once the diagnosis is confirmed, the patient is best treated with gentle extraction using an esophagoscope under general anesthesia. In rare instances where endoscopic removal is not possible, or there is associated perforation, open surgical removal may be necessary. Perforation of the esophagus is the most serious complication to rule out in a patient after extraction of the foreign body. A contrast study to exclude esophageal perforation can be performed before the patient is discharged. If perforation of the esophagus is identified, management is as described in the section on esophageal perforation.

INGESTION OF CAUSTIC MATERIALS

Ingestion of caustic materials, either accidentally (as by children) or intentionally (as by an adult in a suicide attempt), is a medical emergency. Compared with ingestion of acid products, ingestion of alkaline products (e.g., Drano, Liquid Plumber) results in greater full-thickness esophageal injury. Ingestion of acidic material often leads to more superficial injury, and the ability to ingest large volumes of acid is limited by the extreme burning sensation they create in the mouth. The long-term complication from ingestion of caustic material is stricture formation.

Evaluation

The most important aspect of treatment is the early identification of the etiologic agent (e.g., acid, alkaline, specific toxin), because each agent requires a different approach. Second, careful physical examination of the oropharyngeal cavity is required to estimate the severity of injury, and the physician should be prepared for emergent fiberoptic endotracheal intubation, because these patients may develop rapid upper airway edema. Flexible endoscopy is urgently performed to assess the extent of injury and should be performed early (within 24 hours) to minimize the risk of perforation. Injury severity is graded by degree of depth, from superficial first-degree burns to transmural third-degree burns. The risk of perforation and stricture formation increases with the depth of injury.

Treatment

Induced vomiting and neutralization of caustic substances are not suggested because they are potentially harmful and ineffective. Additionally, induced vomiting exposes the esophagus to the caustic substance a second time. Airway maintenance is the first priority, followed by the maintenance of esophageal patency. During initial endoscopic evaluation, if second- or third-degree burns are identified but the stomach is relatively spared, percutaneous gastrostomy may be performed for nutritional intake and future access for string-guided retrograde dilatation to prevent stricture formation. The use of antibiotics as adjuvant therapy is controversial. Steroids have not been proven effective in preventing stricture formation. Other than stricture formation, long-term complications include the increased risk for developing squamous cell cancer of the esophagus. Surgical resection, if indicated because of perforation or refractory stricture formation, is challenging because of extensive scarring in the tissues surrounding the esophagus. Surgical resection frequently requires the use of colon interposition, because the stomach is frequently damaged. If scarring is

deemed too intense to preclude safe esophageal resection, a substernal route for colonic interposition is performed. Figure 12-25 shows an algorithm for caustic ingestion.

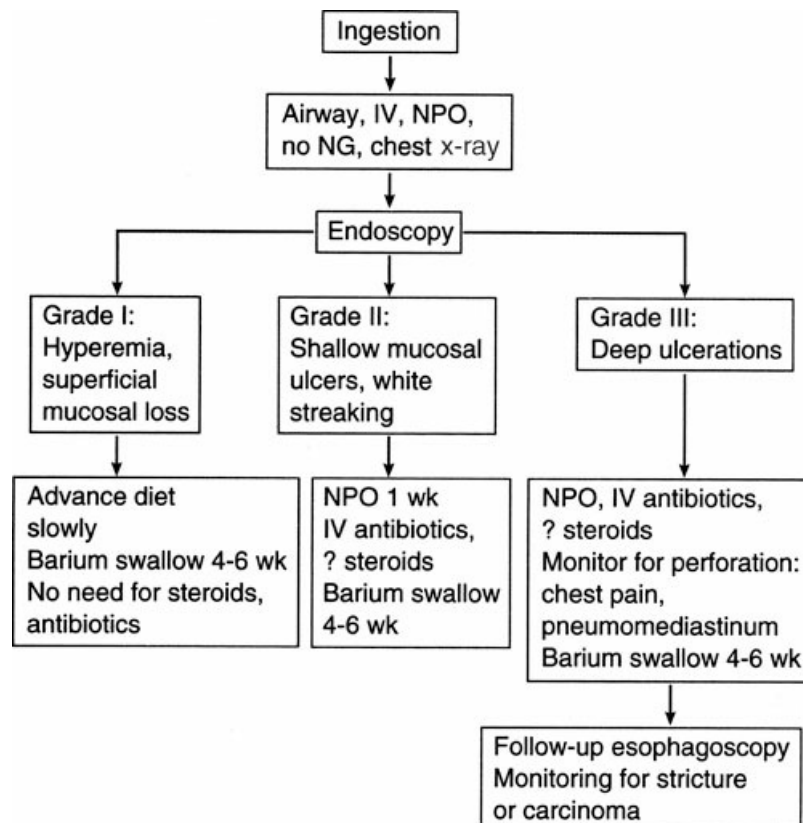

Figure 12-25 Algorithm for caustic ingestion. IV, intravenous; NG, nasogastric tube; NPO, nothing by mouth.

SUGGESTED READINGS

- Jobe BA, Richter JE, Hoppo T, et al. Preoperative diagnostic workup before antireflux surgery: an evidence and experience-based consensus of the Esophageal Diagnostic Advisory Panel. *J Am Coll Surg*. 2013;217(4):586–597.
- Kahrilas PJ, Bredenoord AJ, Fox M, et al. The Chicago Classification of esophageal motility disorders, v3.0. *NeurogastroenterolMotil*. 2015;27:160–174.
- Okusanya OT, Hess NR, Luketich JD, Sarkaria IS. This video demonstrates the key steps in performing a successful robotic assisted minimally invasive esophagectomy. *Asvide*. 2017;4:363.

Sample Questions

Questions

Choose the best answer for each question.

1. A 50-year-old man has the onset of chest pain shortly after he undergoes pneumatic dilatation of the LES to treat achalasia. An upper GI water-soluble contrast study shows free extravasation of the contrast material at the level of the distal esophagus. The decision is made to take the patient

- to the operating room for immediate repair. The best surgical incision to use is a(n)
- A. median sternotomy.
 - B. right thoracotomy.
 - C. left thoracotomy.
 - D. abdominal incision.
 - E. left thoracoabdominal incision.
2. A 50-year-old woman comes to the clinic because of severe heartburn and regurgitation after meals and on lying down. She has been on long-term PPIs with good relief of symptoms but now wants to have antireflux surgery. Her body mass index is 32.4. The preoperative study most useful in predicting symptomatic relief from antireflux surgery is a(n)
- A. contrast barium swallow.
 - B. CT scan of the chest and abdomen.
 - C. upper endoscopy.
 - D. esophageal manometry study.
 - E. 24-hour pH monitoring study.
3. A 43-year-old woman is being considered for antireflux surgery. She has a long history of reflux symptoms that are now only partially controlled with lifestyle changes and a proton pump inhibitor. Upper endoscopy showed a small hiatal hernia and a short segment of intestinal metaplasia, but no evidence of dysplasia. She wants to know the possible advantage of the Toupet (partial) fundoplication when compared with the Nissen (full) fundoplication. The theoretical advantage for the Toupet fundoplication procedure is
- A. reduced morbidity and mortality when compared with the Nissen procedure.
 - B. better long-term relief from GERD.
 - C. reduced postoperative symptoms of dysphagia and gas bloat.
 - D. prevention of malignant progression of Barrett's disease.
 - E. avoidance of a thoracotomy incision.
4. A 74-year-old man has a recent diagnosis of adenocarcinoma of the distal esophagus. He has a long history of reflux and Barrett's esophagus, and a recent upper endoscopy and biopsies confirmed the diagnosis. A staging workup is planned. What is the best study for assessing T (tumor invasion depth)?
- A. Barium swallow
 - B. CT scan with oral and intravenous contrast
 - C. Upper endoscopy with rebiopsy
 - D. PET scan
 - E. EUS
5. A frail 85-year-old man underwent upper endoscopy with dilation and biopsy of a distal esophageal stricture. Concerned about a perforation, the endoscopist obtained a water-soluble

contrast upper GI study that confirmed a perforation. Nonsurgical management is acceptable if

- A. the patient has a new left pleural effusion.
- B. the patient has an obstructing carcinoma.
- C. the patient develops pain.
- D. the perforation is over 24 hours old.
- E. the upper GI study shows leak of contrast, which drains back into the esophagus.

Answers and Explanations

1. Answer: C

The best exposure of the distal thoracic esophagus is through a left thoracotomy. Anatomically, the upper and middle thoracic esophagus runs along the right side of the aorta, but the distal esophagus swings anteriorly and then to the left of the aorta to exit into the abdomen. The esophagus is not accessible through a median sternotomy because it lies in the posterior mediastinum with the heart lying anterior to it. A right thoracotomy is used to expose the proximal and middle thoracic esophagus. A left thoracoabdominal incision is a large morbid incision and is not necessary for the repair of the perforation and to perform a myotomy. For more information on this topic, please see the section on General Anatomy.

2. Answer: E

Evidence of abnormal acid reflux obtained from a positive 24-hour pH study is the best indicator for likely benefit of an antireflux procedure in GERD. The other studies offered earlier can provide additional information on GERD but are not as sensitive in identifying potential surgical candidates for antireflux procedure. A barium swallow can identify a hiatal hernia, associated strictures, or shortened esophagus. A CT scan provides very little additional information but may demonstrate the presence of a hiatal hernia. Upper endoscopy is useful in identifying and monitoring progression of Barrett's disease. Manometric study, when abnormal, is useful in identifying motility dysfunction, which may affect surgical outcome. For more information on this topic, please see the section on Diagnosis under the heading "Gastroesophageal Reflux Disease."

3. Answer: C

Because the Toupet procedure is a partial fundoplication, there is less risk for developing dysphagia or from having difficulty burping when compared with a full encircling fundoplication. Both the Toupet and Nissen procedures can be performed laparoscopically with minimal morbidity and mortality. Because the Nissen is a full fundoplication, many proponents argue that it provides better protection from recurrent reflux. No antireflux procedure has been conclusively shown to prevent or reverse Barrett's disease, and continued periodic endoscopic monitoring is recommended. Both the Toupet and Nissen procedures are usually performed through an abdominal incision. For more information on this topic, please see the section on Surgical Treatment under the heading "Gastroesophageal Reflux Disease."

4. Answer: E

The EUS is the best way to assess the depth of tumor invasion (T stage) and is also useful in identifying adjacent abnormal lymph nodes for fine-needle aspiration (N stage). A barium swallow is a good initial study in the workup of dysphagia and helps locate the level of the lesion. A CT scan may show gross invasion of adjacent structures but cannot differentiate tumor depth. Upper endoscopy is used to obtain biopsies to confirm carcinoma, but depth of invasion cannot be determined from the biopsy specimen. A PET scan is used to identify distant metastasis but does not have the resolution to determine tumor depth. For more information on this topic, please see the section on Diagnosis under the heading “Esophageal Carcinoma.”

5. Answer: E

Conservative management is acceptable if contrast study shows a contained leak that drains back into the esophageal lumen. A new left pleural effusion is indicative of a more severe leak, which should not be managed conservatively. Obstructing lesions cannot be ignored, because any obstructions will exacerbate the leak. Pain is indicative of excessive leak of GI contents into the mediastinum and pleura, which cannot be managed conservatively. Duration of perforation should not dictate whether surgical intervention is or is not pursued. For more information on this topic, please see the section on Thoracic Esophageal Injury.

Stomach and Duodenum

Forrest D. Griffen, John T. Paige, Sajani Shah, and Michael J. Sweeney

ANATOMY

Stomach

The stomach is a gastrointestinal (GI) capacitance organ usually located in the left hypochondrium and epigastrium, interposed between the esophagus and duodenum. There are anatomic relationships with the diaphragm superiorly, the spleen and liver laterally, the pancreas posteriorly, and the greater omentum inferiorly. Normally, the stomach can expand to accommodate a liter or more of ingested food, which it prepares for digestion and absorption.

The gastroesophageal (GE) junction is defined histologically by a mucosal change from squamous to columnar epithelium and functionally by a high-pressure zone known as the lower esophageal sphincter (LES). In healthy individuals, the LES is intraperitoneal, is >2 cm long, and has a resting pressure above 6 mm Hg.

The gastroduodenal junction is marked histologically by a definite mucosal change from gastric epithelium to intestinal epithelium (striated columnar cells with interspersed goblet cells) and functionally by a discrete 1- to 3-cm-long smooth muscle valve known as the pylorus. The pylorus prevents reflux of duodenal contents into the stomach and, in association with the antral pump, controls gastric emptying.

The stomach is divided into three distinct regions on the basis of histologic and physiologic differences. The most proximal portion, the fundus, plays a crucial role in capacitance by undergoing receptive relaxation. As food traverses the pharynx and esophagus, vagal stimulation causes relaxation of the fundus, limiting increases in the intragastric pressure as food is stored. The fundus is the site of the autonomic pacemaker that is responsible for initiating gastric motor activity. The middle portion of the stomach, the corpus, contains most of the acid-producing parietal cells, as well as pepsinogen-producing chief cells and enterochromaffin-like (ECL) cells. The corpus is important for hydrochloric acid (HCl) secretion, storage of gastric contents, and peristaltic grinding against the pylorus. The most distal region, the antrum, contains G cells, which produce gastrin, but not parietal cells. Finally, mucus-secreting goblet cells are found throughout the entire stomach.

The wall of the stomach has four layers: the mucosa, submucosa, muscularis, and serosa. The mucosa is arranged in a coarse rugal pattern and has a complex glandular structure. It is separated from the submucosa

by the muscularis mucosa. Its abundant blood supply arises from the rich vascular network of the submucosa. The muscularis surrounds the submucosa in three layers of smooth muscle: the outermost longitudinal, the middle circular, and the innermost oblique. The gastric pacemaker in the fundus is located in the circular muscle layer. The serosa overlies the muscularis and is the outermost covering.

The arterial blood supply to the stomach includes the right and left gastric arteries, the right and left gastroepiploic arteries, the short gastric arteries, and the gastroduodenal artery (Figure 13-1). Sympathetic innervation parallels arterial flow.

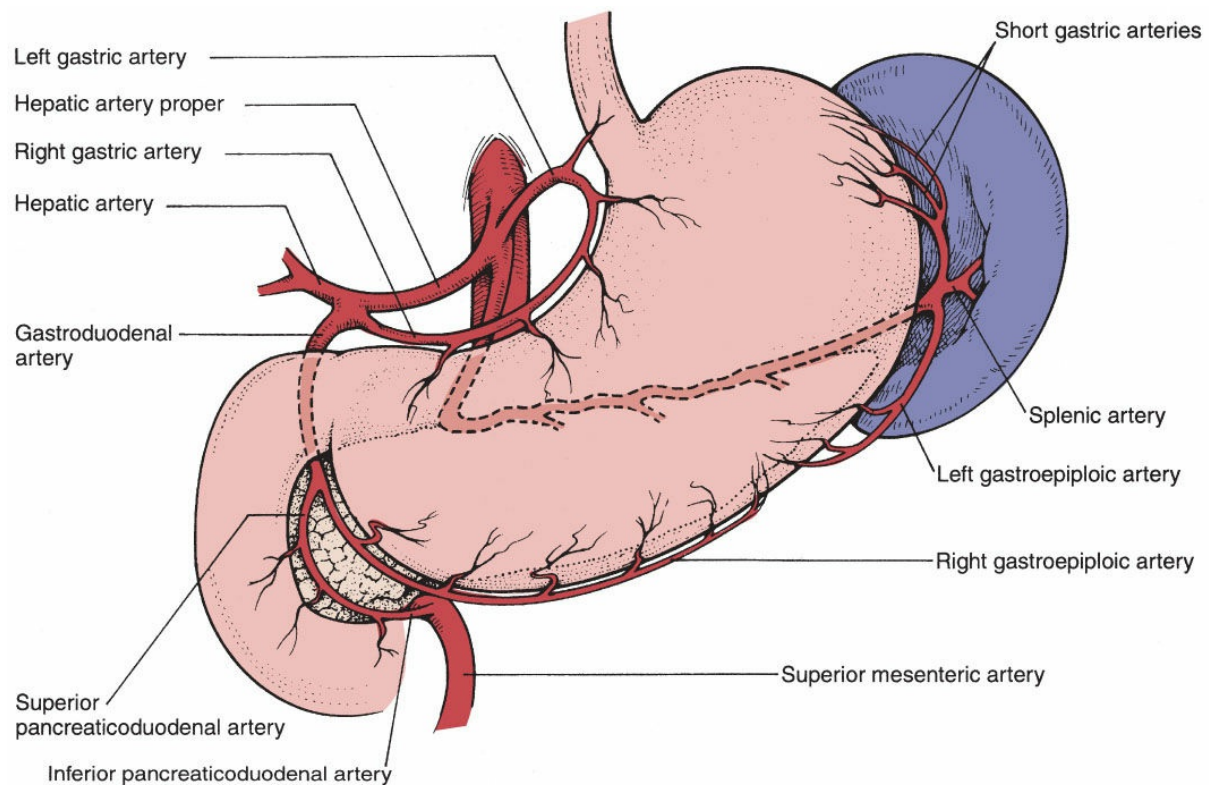

Figure 13-1 The major arteries that supply the stomach. The gastroduodenal artery is located behind the duodenum. Posterior penetrating duodenal ulcers may erode into this artery and cause hemorrhage.

Parasympathetic innervation via the vagus nerves contributes to HCl production by the parietal cell mass and motor activity of the stomach. As the vagus nerves traverse the mediastinum, the left trunk rotates so that it enters the abdomen anterior to the esophagus (Figure 13-2), whereas the right trunk rotates so that it enters posterior to the esophagus. The right vagus gives off a posterior branch to the celiac plexus, from which nerves pass to the midgut (pancreas, small intestine, and proximal colon) and, sometimes, a small branch travels behind the esophagus to innervate the stomach, known as the criminal nerve of Grassi. The left vagus gives off a hepatic branch that passes through the gastrohepatic ligament and innervates the gallbladder, biliary tract, and liver. Below these branches, both vagus nerves continue down the lesser curvature and give off side branches that innervate the stomach and terminal branches that innervate the pylorus (crow's foot).

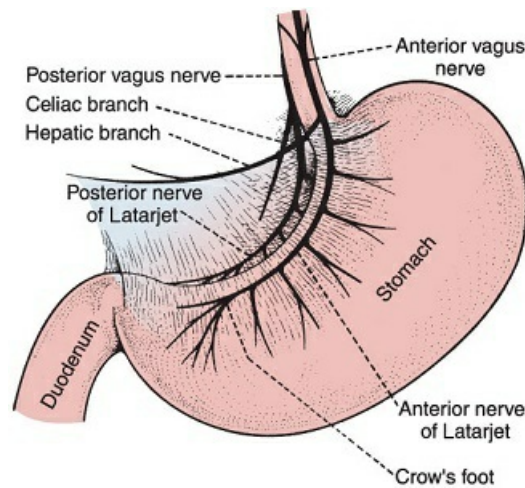

Figure 13-2 Branches of the vagus nerve innervate the stomach, pylorus, and duodenum. If the distal nerve of Latarjet is denervated, the pylorus does not relax in response to normal stimuli.

Duodenum

The duodenum is a mostly retroperitoneal, 25- to 30-cm tube connecting the stomach to the jejunum. Anatomically, it is divided into four regions: the duodenal bulb (first part), the descending duodenum (second part), the transverse duodenum (third part), and the ascending duodenum (fourth part). The duodenum receives enzymes from the pancreas and bile from the liver via the ampulla of Vater at the posteromedial aspect and from the accessory pancreatic duct, which empties through the nearby minor duodenal papilla. The duodenum becomes the jejunum at the ligament of Treitz, where the small bowel becomes an intraperitoneal organ. The descending duodenum contains the intestinal pacemaker.

The duodenum is also an endocrine organ, with secretion of secretin and cholecystokinin (CCK) in response to the arrival of gastric acid and ingested fats. These hormones signal the hepatobiliary system to deliver bile and the pancreas to deliver bicarbonate and digestive enzymes such as trypsin, lipase, and amylase.

The blood supply to the duodenum comes primarily from the gastroduodenal artery and the superior mesenteric artery, although other smaller vessels are contributors (see Figure 13-1). The gastroduodenal artery is the first branch of the proper hepatic artery. It courses immediately posterior to the duodenal bulb and divides into the superior pancreaticoduodenal arcades. The superior mesenteric artery arises from the descending aorta and supplies the inferior pancreaticoduodenal arcades.

PHYSIOLOGY

Hydrochloric Acid Secretion

Gastric acid is secreted under basal and stimulated conditions by the parietal cells. Basal acid secretion occurs in a circadian rhythm, with highest levels occurring during the night and lower levels during the morning hours. When stimulated, the parietal cell proton pumps become activated. Direct blockage of this fundamental step inhibits gastric acid production and proton pump inhibitors (PPIs) work in this manner.

Mechanisms of Acid Stimulation

The capacity of the stomach to secrete HCl is almost linearly related to parietal cell mass. Gastric acid secretion by the parietal cell mass occurs in a sequential order divided into three general phases: cephalic, gastric, and intestinal. Each phase has distinct mechanisms of activation.

Cephalic Phase

This initial phase is mediated by the central nervous system (CNS) and stimulated by the sight, smell, or thought of food that activates afferent neural pathways to the CNS. Efferent activity proceeds from the hypothalamus to the stomach via the vagus nerve. Acetylcholine (ACh) release by the vagus has three actions including direct parietal cell stimulation, antral cell stimulation to release gastrin, and ECL stimulation to release histamine. Surgical division of the vagal nerves supplying the parietal cell mass blunts this parasympathetic response, decreasing acid secretion.

Gastric Phase

The gastric phase is activated once the food enters the stomach. Stretch receptors within the stomach activate intragastric parasympathetic reflex pathways that promote further ACh release. In addition, chemical and stretch receptors within the antrum detect alkalinization, antral distension, and the presence of amino acids. In response, the G cells release gastrin, which promotes HCl secretion. Gastrin is the most potent stimulus for acid secretion in humans.

Intestinal Phase

The intestinal phase of gastric acid production occurs with the arrival of the products of digestion in the small intestine. Release of various serum peptides occurs; some of them stimulate gastric acid output, whereas others are inhibitory. The parietal cell H_2 receptor may play an important role in this phase of acid secretion.

Mechanisms of Acid Suppression and Mucosal Protection

When stimulated, the parietal cell mass in the stomach can drop the pH to as low as 1.0. In this acidic environment, pepsinogen is activated to pepsin and begins to hydrolyze proteins into peptones and amino acids.

Endocrine-Mediated Acid Suppression

The release of acidic chyme into the duodenum stimulates the secretion of numerous gut-inhibiting hormones that help suppress gastric acid production. Secretin plays an important role in this suppression, and its secretion is stimulated by luminal acidity, biliary salts, and fatty acids. In turn, secretin inhibits gastrin release, gastric acid secretion, and gastric motility. Somatostatin secretion is stimulated by a drop in gastric pH and acts directly on the parietal cells to inhibit acid secretion. In addition, it inhibits gastrin release when gastric luminal pH drops to <1.5 . Finally, somatostatin reduces histamine release from ECL cells. CCK and gastric inhibitory polypeptide, both released by cells in the duodenum, also act to suppress gastric acid production. Thus, an enterogastric feedback mechanism exists in which duodenal peptides help suppress acid production in the stomach once food enters the intestines.

Gastric Mucosal Protection

Within the stomach is a sophisticated, highly efficient barrier system that protects the gastric mucosal lining

from caustic injury and digestion. The first barrier is a mucus–bicarbonate layer made of a mucopolysaccharide that attaches to the luminal surface of the gastric mucosa and impedes diffusion of ions and molecules such as pepsin into the cells. As a result, even though the pH in the stomach may drop to as low as 1.0, the pH at the luminal surface of the mucosal cells rarely falls below 7.0. When this mechanism is not functioning adequately, as seen in *Helicobacter pylori* infection, damage to the mucosa can occur, and gastritis or gastric ulcers can result. The second barrier is prostaglandins (PGs) that play an important role in gastric epithelial defense/repair by stimulating mucus–bicarbonate secretion by epithelial cells, inhibiting HCl secretion by parietal cell, and improving gastric mucosal blood flow.

Vitamin B₁₂ (Cobalamin) Absorption

Vitamin B₁₂ is a water-soluble vitamin with a key role in the normal functioning of the nervous system and in the formation of blood cells. The stomach and duodenum play an important role in vitamin B₁₂ (cobalamin) absorption in the terminal ileum as absorption requires binding with intrinsic factor (IF). This glycoprotein is produced by the parietal cells in the stomach and binds to vitamin B₁₂ after pancreatic proteases have isolated it in the proximal small bowel.

Duodenal Bicarbonate Secretion

Duodenal mucosal protection begins with mucus produced by Brunner’s glands, helping to create a protective barrier over the mucosa. In response to mucosal irritation, the duodenal cells secrete sodium bicarbonate at a rate up to six times greater than that of the stomach. As a result, the sodium bicarbonate can neutralize all of the hydrogen ions that are normally presented to the duodenal bulb. Additional bicarbonate comes from the pancreas. However, it only neutralizes a small amount of the total acid load.

BENIGN GASTRIC DISEASE

Gastric Ulcer Disease

Peptic ulcer disease (PUD) includes benign ulcers of the stomach and duodenum. In most cases, gastric and duodenal ulcers have similar pathophysiologies, clinical presentations, medical therapies, and surgical indications. The differences, such as the risk of underlying malignancy in gastric ulceration, inform evaluation and management. This chapter discusses each entity in separate sections to emphasize such differences. Because much overlap exists, the section on duodenal ulcer disease will address similarities.

In recent decades, the development of improved medications has shifted PUD treatment algorithms dramatically away from surgery. An additional factor is the improved understanding of the etiologic role of *H. pylori* and nonsteroidal anti-inflammatory drugs (NSAIDs). *H. pylori* infection and NSAID use are the etiology of most benign gastric ulcer disease worldwide. *H. pylori* and NSAIDs promote ulcer formation by altering the balance between the protective and potentially harmful components of the gastric environment. Tobacco use is also an important risk factor. Although alcohol is a strong promoter of acid secretion, its role in ulcerogenesis remains uncertain.

H. pylori infection causes chronic active gastritis, with deregulation of gastrin and acid secretion. NSAIDs and aspirin are cyclooxygenase (COX) inhibitors. COX-1 and COX-2 are critical enzymes needed for the

synthesis of PGs. PGs are essential for the protective barrier in the stomach and duodenum against the harmful effects of acid, hence the ulcerogenic effects of these medications.

Classification

Before the current understanding of the causes of PUD, a classification scheme for gastric ulcers was developed. It was based on anatomic location and traditional insights into the pathophysiology and was used to direct surgical care toward minimizing postgastrectomy problems and optimizing acid control when efficacious. Type I gastric ulcers are the most common and occur along the lesser curvature of the stomach in the zone above the antrum. Type II gastric ulcers arise in combination with duodenal ulcers. Type III gastric ulcers develop in the prepyloric region. Type IV gastric ulcers are the least common and occur high on the lesser curve near the GE junction. Types I and IV are associated with normal or low acid output; types II and III are associated with gastric acid hypersecretion, like duodenal ulcers.

The characteristics and behavior of *H. pylori* likely explain the patterns behind the above-noted classification scheme for gastric ulcers. These small, curved, microaerophilic, Gram-negative rods spread from person to person via gastro-oral or fecal-oral transmission and can colonize the antrum of the stomach, causing local mucosal inflammation. In patients with a high gastric acid output, this colonization can extend distally into the duodenal bulb. In patients with a low gastric acid output, the colonization spreads more proximally into the cardia, with particularly dense activity at the transition zone between the antrum and the cardia. Such observations help explain why type I and IV gastric ulcers are associated with low acid output, why type II ulcers are associated with duodenal ulcers, and why type II and III ulcers are associated with acid hypersecretion.

NSAID-induced ulcers fall outside the above classification system. They can occur anywhere in the stomach and respond differently to treatment. Consequently, some authors have proposed an additional type V classification for gastric ulcerations because of NSAIDs.

Clinical Presentation and Evaluation

The clinical presentation of benign gastric ulcers depends on the severity of the disease process. In uncomplicated gastric ulcers, patients typically complain of a characteristic gnawing epigastric pain that can radiate to the back. Often, because this pain is associated with ingestion of food, patients develop anorexia and weight loss. In cases of complicated gastric ulcers, patients may or may not have these antecedent symptoms prior to perforation or bleeding. Up to 10% of NSAID-induced ulcers present with a complication without warning. The presentation, evaluation, and initial treatment of complicated gastric ulcers follow the description for complicated duodenal ulcers presented later in this chapter.

Evaluation of a patient suspected of having an uncomplicated gastric ulcer begins with a thorough history and physical examination. In addition to determining the duration and character of symptoms, risk factors are sought. In particular, current tobacco or NSAID use, prior PUD, and history of *H. pylori* infection are important to determine. Physical examination should focus on searching for signs of a malignant process.

Esophagogastroduodenoscopy (EGD) confirms the presence of an ulcer. This study involves the passage of a scope from the mouth into the esophagus, stomach, and duodenum. The mucosa is examined in detail. Photographs provide documentation and allow for comparison in subsequent evaluations of healing. Because of the 2% to 4% risk of underlying malignancy, all gastric ulcers require multiple biopsies at the time of

endoscopy to establish the presence or absence of carcinoma. Endoscopic features suggestive of malignancy include elevated ulcer border and/or large (>3 cm) ulcer size. Biopsy specimens should include samples incorporating the margin of the ulcer. Cytology and brushings are also helpful as an adjunct to biopsy. Despite such guidelines, false-negative results are still possible because of the small sample size of the biopsy specimens. The presence of achlorhydria in a patient with gastric ulceration is also suggestive of a malignant process. Finally, all patients with gastric ulcers, like those with duodenal ulcers, require testing to determine the presence or absence of *H. pylori* infection. Endoscopy can provide such samples.

A less invasive diagnostic modality, which is still occasionally used, is an upper GI series: a fluoroscopic examination of the esophagus, stomach, and duodenum during ingestion of a barium or Gastrografin meal. The patient is required to drink a specified amount of contrast solution. Multiple x-rays are taken as the contrast passes through the stomach and into the duodenum. A small crater is typically seen extending outward from the stomach (Figure 13-3). The disadvantage of this test is that biopsies for malignancy and active *H. pylori* infection are not possible. In addition, an upper GI series is less sensitive and less specific than upper endoscopy, hence the subsequent need for belated endoscopy when symptoms persist in spite of empiric therapy.



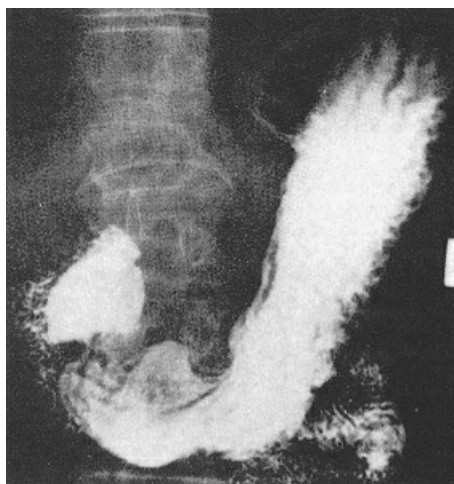

Figure 13-3 Moderate-sized ulcer seen on lesser curve of distal stomach in this barium upper gastrointestinal study.

Medical Treatment

First-line therapy for uncomplicated gastric ulcer disease is medical and follows guidelines similar to those for uncomplicated duodenal ulcer disease. In brief, this regimen includes cessation of all potential ulcerogenic agents (tobacco, NSAIDs, aspirin, steroids, alcohol), treatment of *H. pylori* infection with appropriate antibiotics, and acid-suppression therapy.

Additional options for gastric ulcer treatment include the administration of cytoprotective agents such as sucralfate and misoprostol. Sucralfate is an aluminum salt containing sulfated sucrose. On ingestion, the sucrose polymerizes, coating the gastric ulcer with a protective barrier that prevents further injury. Misoprostol is a PGE1 analogue that promotes gastric mucosal protection by enhancing the defensive mechanisms of the gastric lining. These medications are especially applicable to ulcers caused by NSAIDs.

Repeat endoscopy is mandatory after initiating medical treatment of a gastric ulcer. After 6 weeks, the

ulcer should show substantial (>50%) healing. Although another course of medical therapy followed by endoscopy may be applied, failure of a gastric ulcer to heal completely with adequate medical therapy and follow-up is highly suggestive of an underlying malignant process. As such, multiple biopsy specimens of the margin of the ulcer are obtained at each EGD. Despite the best efforts of pathologists and endoscopists, false-negative results occasionally occur. Other tests such as endoscopic ultrasound can further characterize a lesion. In the absence of definitive diagnosis, failure of ulcer healing is an indication for elective operation unless compelling comorbidities exist.

Surgical Treatment

Standard operative therapy for nonhealing gastric ulcers includes complete excision because of the possibility of malignancy. For ulcer types I, II, and III, a generous antrectomy (50% gastrectomy) is most commonly performed, and GI continuity is restored to the proximal duodenum (Billroth I reconstruction), a loop of proximal jejunum (Billroth II reconstruction, Figure 13-4), or a transposed limb of jejunum isolated from biliopancreatic secretions (Roux-en-Y reconstruction). Patients with types II and III ulcers often receive vagotomies in addition to antrectomy to further decrease gastric acid secretion. Type IV ulcers, given their proximal location, may require total or near total gastrectomy with Roux-en-Y reconstruction. Complete local excision is also an option in some cases. Every resected gastric ulcer must undergo careful histologic review to verify that the ulcer crater does not contain a hidden gastric carcinoma.

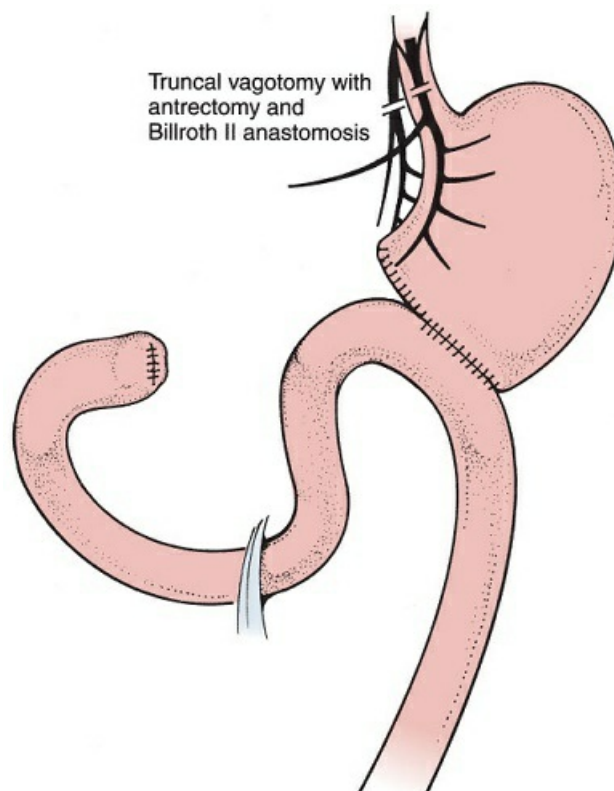

Figure 13-4 In a Billroth II reconstruction, the duodenum is not attached to the stomach; the stomach is anastomosed to a proximal loop of jejunum. This procedure is particularly useful when the duodenum is extensively scarred.

Urgent or emergent operations are sometimes required for gastric ulcers associated with bleeding, perforation, or obstruction. Except for modifications required to address the heightened risk for cancer associated with stomach ulcers, the surgical care mirrors the care for complicated duodenal ulcer disease outlined in the section on duodenal ulcers that follows.

Acute Gastritis

Acute gastritis is an inflammation of the stomach mucosa that may be associated with erosions and hemorrhage. Presenting symptoms vary and may include nausea, vomiting, hematemesis, melena, or hematochezia. *H. pylori* infection, NSAID or aspirin use, bile reflux, alcohol ingestion, radiation, and local trauma can all cause this inflammatory response. Treatment involves acid suppression, removal of the noxious agent, occasional gastric decompression, and nutritional support.

Stress Gastritis

Stress is another important cause of acute gastritis. Patients develop mucosal erosions beginning in the proximal stomach and progressing rapidly throughout the rest of the organ. Classic presentations include ulcer formation in major burn victims (Curling's ulcer) and patients with CNS injury (Cushing's ulcer). This form of gastritis may also occur in other critically ill patients, such as those with severe trauma or organ failure. Medical prophylaxis includes PPIs and H₂ blockers. Prophylaxis should be started early in critical illness, because stress gastritis typically develops within 48 hours of the onset of physiologic stress.

Once stress gastritis is present, aggressive acid suppression is essential. Intraluminal pH should not decrease below 4.0. Treatment includes intravenous administration of PPIs or H₂ blockers. Alternatively, direct antacid administration into the stomach via a nasogastric tube is an option. Sucralfate and misoprostol are helpful adjuncts.

Hemorrhage is the most common complication of stress gastritis, and it may be life-threatening. It may present with bloody stools or emesis, or during nasogastric suction. An unexplained drop in blood count or hemodynamic instability may indicate bleeding. Immediate treatment should focus on initial fluid resuscitation and stabilization. Upper endoscopy confirms the diagnosis and may require gastric lavage before or during the procedure to clear the stomach of clots. Treatment of isolated sites of bleeding includes electrocautery, heater probe, injection of vasoconstrictive agents, or laser therapy. Optimization of acid suppression is undertaken, and preparations are made with the blood bank for immediate or subsequent transfusion as clinical parameters mandate. Serial blood counts guide therapy and track the clinical course.

In cases of persistent bleeding, aggressive interventions are required. Selective visceral angiography (typically of the left gastric artery) with embolization is one option, and operative therapy is another. Oversewing the bleeding erosions, with or without vagotomy and pyloroplasty (see section on Complicated Peptic Ulcer Disease), is an expeditious, conservative procedure that controls hemorrhage in approximately 50% of patients. If bleeding continues or recurs, total gastrectomy is the next line of therapy.

Mallory-Weiss Syndrome

Upper GI hemorrhage secondary to linear tearing of the mucosa at the GE junction is a well-described

phenomenon known as Mallory-Weiss syndrome. Typically, these tears form after episodes in which a strong Valsalva maneuver causes mechanical stress on the mucosa in this region. Retching (often from acute alcohol intoxication), heavy lifting, childbirth, vomiting, blunt abdominal trauma, and seizures have all been associated with the syndrome. Patients typically present with hematemesis, melena, or hematochezia. Evaluation focuses on hemodynamic assessment and verification of a tear as the bleeding source. A nasogastric tube is placed, and gastric lavage is performed. The presence of blood should prompt endoscopic evaluation. The tears are visualized on retroflexion of the flexible endoscope. Nuclear scintigraphy or selective angiography can also provide a diagnosis if endoscopy is unavailable. Laboratory investigations should include determination of coagulation parameters, serial blood counts, and blood sample for type and crossmatch.

Initial therapy involves fluid resuscitation and stabilization with initiation of acid suppression with either PPIs or H₂-receptor blockers. Most bleeding will stop without further intervention; however, if bleeding persists, repeat endoscopy is undertaken. Electrocautery, heater probe, or injection therapy are options to stop the bleeding. Selective angiography with embolization may also be therapeutic. Surgery is a last resort. The presence of subserosal staining along the lesser curve at the time of exploration is pathognomonic. Gastrotomy with oversewing of all tears is undertaken.

Gastric Polyps

Gastric polyps are rare, but, with the increased utilization of diagnostic upper GI endoscopy, physicians are encountering more of them. These polyps may be hyperplastic or adenomatous in nature. Hyperplastic polyps are more common and are typically benign, although rare cancerous transformation occurs. Adenomatous polyps have a higher risk of malignant degeneration, especially those >1.5 cm. When they encounter gastric polyps, physicians should consider the possibility of other polyps within the GI tract and polyposis syndromes.

One example is Peutz-Jeghers syndrome, characterized by the presence of multiple benign polyps in the small intestine, involvement of other portions of the GI tract, and melanin spots on the lips and buccal mucosa. Peutz-Jeghers syndrome is an autosomal dominant trait that has a high degree of penetrance. In these patients, the tumors are hamartomas and are infrequently malignant, making conservative management appropriate.

MALIGNANT GASTRIC DISEASE

Adenocarcinoma of the Stomach

Approximately 95% of stomach cancers are adenocarcinomas. Worldwide, gastric adenocarcinoma remains a leading cause of cancer-related death. Its overall incidence, however, has been steadily declining over the last 50 years. Marked regional variability exists. Although the frequency of adenocarcinoma in the United States and Europe remains relatively low, it is considerably higher in Asia, particularly Japan and China. High rates also exist in Russia, Chile, and Finland. Environmental factors, especially diet, are thought to account for this discrepancy, because émigrés from these high-risk areas who settle in the United States have a lower incidence of the disease.

Important risk factors for gastric adenocarcinoma include *H. pylori* infection, pernicious anemia, achlorhydria, gastric adenomatous polyps, and chronic gastritis. A history of caustic injury from lye ingestion

also increases the risk of malignant degeneration.

Classification of Gastric Adenocarcinoma

Gastric cancers are often categorized by their appearance at endoscopy: They may be ulcerated, polypoid, scirrhous, or superficial spreading. Of these, ulcerated carcinomas are by far the most common. Even though some differences in prognosis do exist between certain subtypes, the prognostic value of this classification system is limited.

Two distinct histologic types of gastric adenocarcinoma exist: intestinal and diffuse. Both are associated with *H. pylori* infection. The intestinal type is well differentiated and has the better prognosis. It is more common in regions with a high incidence of disease. Typically, it occurs in older patients and spreads hematogenously. The diffuse type is poorly differentiated with characteristic signet ring cells. It occurs in younger patients and has an association with blood type A. It spreads via the lymphatics and local extension.

Linitis plastica is the term used to describe gastric cancers that diffusely infiltrate the wall of portions or all of the stomach. In this situation, the stomach can look like a leather bottle. Patients with this variant of gastric cancer have a particularly poor prognosis.

Clinical Presentation and Evaluation

The clinical presentation of gastric adenocarcinoma depends on its stage. Early cancers are usually asymptomatic. As a result, they often go unrecognized until later in their progression. In Japan, these cancers are diagnosed early because of an aggressive endoscopic screening protocol. The low incidence of gastric carcinoma in the United States makes the cost of such a program prohibitive.

More advanced disease leads to the development of symptoms. Patients can complain of vague epigastric pain similar to that produced by gastric ulceration. This pain syndrome can be present for an extended period. Unexplained weight loss is another early complaint. As the disease progresses, patients begin to have more specific symptoms such as dysphagia, hematemesis, melena, nausea, or vomiting. Patients may also present with new-onset iron deficiency anemia or guaiac-positive stools.

The initial evaluation for a patient suspected of having gastric carcinoma begins with a thorough history and physical examination. Risk factors are determined, and enquiries made regarding lack of energy and unintentional weight loss. Physical examination should focus on signs of advanced disease. An enlarged left supraclavicular lymph node (Virchow's node) or a palpable umbilical nodule (Sister Mary Joseph's nodule) indicates distant spread. Additionally, a palpable rectal ridge (Blumer's shelf) or the presence of ascites suggests peritoneal dissemination. All these findings are ominous signs and worrisome for extensive disease. On abdominal examination, the presence of an epigastric mass may indicate a locally advanced tumor.

Diagnostic workup and clinical staging should follow the National Comprehensive Cancer Network (NCCN) consensus guidelines. Upper endoscopy is essential to characterize the location and extent of disease. Additionally, multiple biopsies of the lesion are required to obtain a histologic diagnosis. Endoscopic ultrasound helps to determine the depth of tumor invasion and the presence of enlarged lymph nodes, which are important aspects of staging. Because metastatic spread to the lungs, liver, ovaries (Krukenberg's tumor), and other sites may be present, imaging studies to rule out such involvement are necessary. A chest radiograph and computed tomography (CT) of the abdomen and pelvis are important screening modalities. Positron

emission tomography (PET) is useful for detecting advanced disease and should be considered during clinical staging. Most surgeons use PET selectively, especially for patients with high clinical stages determined by standard diagnostic modalities and others considered at high risk for surgery. Laboratory investigations include a complete blood cell count, electrolytes, creatinine level, and liver function tests. Upper GI series is not necessary and can miss some cancers, especially the superficial spreading subtype.

Because gastric carcinoma can spread intra-abdominally, metastasis to the peritoneum and the omentum may occur. Such lesions are difficult to identify using conventional CT. As a result, laparoscopy has a place in the staging armamentarium. Patients who do not have any evidence of metastatic disease on initial workup may undergo laparoscopic staging. During this procedure, abdominal exploration should search for evidence of peritoneal, hepatic, or omental disease. Any suspicious lesions are biopsied, abdominal washings taken, and the local extent of tumor determined. The presence of metastatic disease or positive washings preclude curative resection and can help avoid an unnecessary laparotomy. Like PET, most surgeons use staging laparoscopy selectively on the premise that these refinements in tumor/node/metastasis (TNM) clinical staging are critically important only for subsets of gastric cancer patients.

Treatment

Complete surgical resection for cure of gastric adenocarcinoma is undertaken in the presence of localized disease. For distal lesions, radical subtotal gastrectomy, removing approximately 85% of the stomach and the omentum, is the preferred intervention. Frozen section confirmation of the proximal portion of the resected specimen is mandatory to verify that it is free of tumor involvement. Only after such verification is GI continuity restored by means of a Roux-en-Y gastrojejunostomy or a Billroth II anastomosis. Total gastrectomy is required for either large distal lesions or proximal tumors. When needed for a curative resection, splenectomy, distal pancreatectomy, and/or partial colectomy may also be included in an en bloc resection.

The appropriate extent of lymph node dissection at the time of resection is controversial. The Japanese favor radical lymphadenectomy, which includes nodal basins beyond the nodes in the perigastric area. In the United States, most surgeons limit nodal dissections to nodes immediately adjacent to the tumor and excised with perigastric vasculature. Comparisons between the two approaches in Japanese literature point toward improved survival in those patients having the radical lymph node removal. Western countries have not duplicated these results. In fact, the more extensive dissections seem to cause higher morbidity without a survival benefit. The differences have not yet been reconciled.

Whereas the TMN staging system is used for *clinical* staging preoperatively to guide preoperative care, operative care, and care for patients that are not selected for surgery, it is also used postoperatively for *pathologic* staging. Using information gained from the gross and microscopic examination of the resected specimen, pathologic staging is the best predictor of survival and the best guide for postoperative care. These insights facilitate an understanding of the neoadjuvant and adjuvant care that rounds out the multidisciplinary approach to the treatment of gastric cancer.

Pre- and postoperative chemotherapy with or without radiation as an adjunct to surgery have all demonstrated efficacy. Specifically, preoperative chemotherapy with or without radiation is recommended for resectable lesions that, based on TNM classification, clinically appear to invade beyond the lamina propria or

that have positive nodes. Less invasive lesions (i.e., those only invading the submucosa as determined by endoscopic ultrasound) can be excised without neoadjuvant care. Postoperative chemotherapy with or without radiation is used slightly more broadly and is recommended after surgical resection except in the few cases where the tumor only invades the mucosa. Agents currently in common use include Fluorouracil, Docetaxel, Oxaliplatin, Leucovorin, Epirubicin, Cisplatin, and Capecitabine.

As mentioned earlier, the best cure rates come from Japan, where there is a high percentage of the superficial spreading type. Even with this type of tumor, the 5-year survival rate is <50%. In most studies from English-speaking countries, curative resection is associated with a 5-year survival rate of less than 10%. Early diagnosis is key, as reflected in studies in patients who had an incidental carcinoma found during stomach surgery for supposed benign disease; in these instances, 5-year survival rates approach 75% in patients with metastatic disease. Chemotherapy and/or radiation is frequently helpful. Palliative resections should be limited to bypass obstruction or control bleeding. Endoscopic stent placement and laser therapy are also palliative options. Chemotherapy and radiation offer little help in these complicated cases. If the disease has been understaged and, in hindsight, ill-advised surgery reveals unexpected metastases, palliative resection is optional. Palliative therapy should focus on quality of life.

Gastric Lymphoma

The stomach is the primary site of almost two-thirds of all GI lymphomas. Patients with gastric lymphoma tend to be older, and the non-Hodgkin's variant predominates. Patients typically present with symptoms similar to those seen in gastric adenocarcinoma: upper abdominal pain, unexplained weight loss, fatigue, and bleeding. Endoscopy with tissue biopsies provides the diagnosis. Sometimes, however, the presence of lymphoma is only determined at the time of surgical exploration. Workup should follow that undertaken for any lymphoma to determine its stage, including chest radiography, abdominal CT, and bone marrow biopsy.

The treatment of primary gastric lymphoma is somewhat controversial. Most specialists advocate chemotherapy alone, citing high 5-year survival rates in early stage disease. Such treatment, however, runs the risk of causing gastric perforation or hemorrhage, necessitating surgical intervention. Representing a distinctly minority opinion, others believe that operative resection of grossly involved tissue is a better option. Such treatment can be followed with chemotherapy or radiation treatment. When the lesion is confined to the stomach, the 5-year survival after resection can approach 75%.

GI Stromal Tumor

Formerly known as leiomyomas and leiomyosarcomas, gastrointestinal stromal tumors (GISTs) are submucosal growths of the GI tract arising from a variety of cell types. The stomach is the most common site for these masses. GISTs can behave as either benign or malignant tumors. Unless direct invasion is present, differentiation between the two is difficult if not impossible. If direct invasion is absent, many pathologists prefer to grade these tumors as to their relative risk of subsequent aggressive (malignant) behavior. Large tumor size (>6 cm) and tumor necrosis suggest the likelihood of malignant behavior. The finding of more than 10 mitotic figures per 50 high-power fields is evidence for malignancy.

The clinical presentation of GISTs is similar to other gastric tumors. Many patients are asymptomatic. Nonspecific abdominal pain can occur. Bleeding and obstruction can be manifestations. Some patients present

with an abdominal mass. Evaluation typically involves upper endoscopy, which reveals a submucosal mass. Central ulceration may be present. Biopsy is usually nondiagnostic. Endoscopic ultrasound can help. Abdominal CT determines the tumor size, presence of invasion, and evidence of metastasis. The liver is the most common site for disseminated disease. Spread to lymph nodes occurs infrequently.

Treatment of a stomach GIST involves local excision. A margin of 2 to 3 cm should be included in the resection specimen of larger tumors, but negative margins only are required for smaller lesions. For tumors that manifest malignant behavior, chemotherapy using imatinib mesylate has been effective. Some large, invasive tumors can be downstaged with preoperative imatinib. Genetic testing to establish the c-KIT and PDGFRA (platelet-derived growth factor receptor alpha) mutation status of the tumor helps to determine the relative efficacy of imatinib.

BENIGN DUODENAL DISEASE

Uncomplicated Duodenal Ulcer Disease

In the United States, duodenal ulcers account for the majority of PUD. They typically form in the duodenal bulb. *H. pylori*, NSAIDs, and tobacco are important risk factors. Importantly, duodenal ulcers rarely harbor underlying malignancy, making their workup and treatment different from those of gastric ulcers. Dramatic changes in the understanding and treatment of this disorder have occurred since the identification of *H. pylori* as an ulcerogenic agent and the development of effective acid suppression medications.

Clinical Presentation and Evaluation

The clinical presentation of uncomplicated duodenal ulceration can be similar to that of uncomplicated gastric ulcer disease. Patients often complain of a burning epigastric abdominal pain that is gnawing in character with radiation to the back, especially with ulcers located in the posterior duodenal bulb. Unlike uncomplicated gastric ulceration, however, the pain typically is worse with fasting, occurs 1 to 3 hours after food ingestion, and awakens patients from sleep. The use of over-the-counter acid suppressants or eating relieves the pain, and consequently, a recent history of weight gain may be noted.

A thorough history and physical examination remain important components of the initial evaluation of the patient suspected of having uncomplicated duodenal ulceration. In addition to characterizing the nature of the pain, risk factors are determined. They include a history of PUD, prior *H. pylori* infection, NSAID ingestion, or tobacco use. Physical examination focuses on the abdomen. Mild epigastric tenderness on palpation may be present. Pallor, orthostasis, and guaiac-positive stools are signs of occult blood loss.

Current Diagnostic Testing

Today, the diagnosis of uncomplicated duodenal ulceration is often empirical. In the patient with typical signs and symptoms, noninvasive testing for the presence of *H. pylori* infection is undertaken. Both quantitative and qualitative serologic antibody testing exist. These studies have the advantage of low cost and wide availability. Their accuracy, however, depends on the probability of infection. In developed countries, they are particularly useful at identifying active *H. pylori* infection among younger patients, because of its low incidence. The presence of antibody in older individuals, however, is a less reliable indicator of active disease, because it can persist for years after successful eradication of infection.

Other useful noninvasive diagnostic studies are the urease tests. They identify the presence of *H. pylori* infection by indirectly detecting the organism's urease activity. Urease hydrolyzes urea into ammonia and carbon dioxide. The increased carbon dioxide is detected in either the blood or breath of the patient. PPIs and bismuth compounds must be withheld several weeks prior to such testing to prevent false-negative results. The main advantage of the urease tests is that they identify only active disease. They are also useful in documenting successful eradication of the bacteria.

A final noninvasive study is the fecal antigen test, which identifies the presence of *H. pylori* using antibodies. Like the urease tests, it is positive only during an active infection. Again, care must be taken when interpreting results in patients on PPIs and bismuth compounds. It is helpful in verifying eradication of the bacteria after therapy.

Upper endoscopy is the diagnostic modality of choice and should be employed in patients with characteristic symptoms. In such cases, endoscopy provides a means of direct visualization and characterization of the ulceration. Additionally, it can also identify concomitant disease or suggest an alternative diagnosis. Finally, it provides a means of obtaining biopsies. Rarely, samples are taken from a mass associated with the duodenal ulceration. More typically, gastric tissue is obtained to test for the presence of *H. pylori*. Because this infection is typically confined to the distal stomach in duodenal ulcer disease, these samples should be taken from the antrum. Both tissue culturing and histologic review can detect the organism. These methods are, however, time consuming and expensive. An alternative method is the rapid urease test. A tissue biopsy (usually antral) is placed on a pH-sensitive indicator containing a large amount of urea. In the presence of *H. pylori*, the urease produces ammonia and carbon dioxide, altering the media pH and producing a color change (*Corynebacterium*-like organism test). Like its noninvasive counterparts, it is positive only during active infection. Because these studies are inexpensive and quick, they have become a popular means of bedside screening for the presence of *H. pylori* after routine endoscopy. Finally, they are useful in verifying complete eradication of infection after appropriate therapy.

Treatment

The treatment of uncomplicated duodenal ulcer disease is nonoperative and focuses on promoting ulcer healing and preventing its recurrence. To this end, ulcerogenic agents such as tobacco and NSAIDs (including aspirin) are discontinued, and acid-suppression therapy instituted. Eradication of *H. pylori* infection is mandatory. Unfortunately, this organism is tenacious, and antibiotic resistance has increased.

Therapeutic regimens combine antibiotic therapy with acid suppression medications (PPIs or H₂-receptor antagonists). Current guidelines recommend treatment for 14 days. First-line regimens include nonbismuth or traditional bismuth quadruple therapy. Clarithromycin-based triple therapy is now limited to regions with low Clarithromycin resistance. Second-line regimens include Levofloxacin-based triple therapy. Third-line regimens focus on the antibiotic resistance profile of the *H. pylori* organism. Because of antibiotic resistance, patients should undergo some form of testing for the presence of *H. pylori* after treatment. Eradication of *H. pylori* leads to more rapid healing of duodenal ulcers, resolution of gastritis, and lower recurrence rates for both duodenal and gastric ulcers.

Acid-suppression therapy continues until the ulcer heals. If the etiology of the ulcer is apparent, PPIs or H₂-receptor antagonists are discontinued after a relatively short time interval. If the etiology of the ulcer is

unclear, they should continue until its cause is determined and treated.

Complicated Peptic Ulcer Disease

Complicated PUD has four main manifestations: perforation, hemorrhage, gastric outlet obstruction, and intractability. As a result, the presentation, evaluation, and initial treatment of complicated duodenal ulcer disease and complicated gastric ulcer disease are similar. Differences in care can arise at the time of surgical intervention.

Clinical Presentation and Evaluation

The type of complication determines the clinical presentation and evaluation. Patients with perforated ulcers present with acute onset of severe epigastric pain. Often, they are able to report the exact time of day that the symptoms began. Physical examination usually reveals tachycardia and evidence of a rigid (surgical) abdomen resulting from diffuse chemical peritonitis. Occasionally, however, a more localized peritonitis may develop as gastric acid drains into the right paracolic gutter. In such cases, the patient presents with right lower quadrant rebound tenderness very similar to that seen in acute appendicitis. Evaluation should include an upright chest radiograph. Evidence of free intraperitoneal air (pneumoperitoneum) outlining the diaphragm or liver is diagnostic of a perforated intra-abdominal viscus (Figure 13-5). Patients should also have a complete blood count and basic metabolic panel drawn.

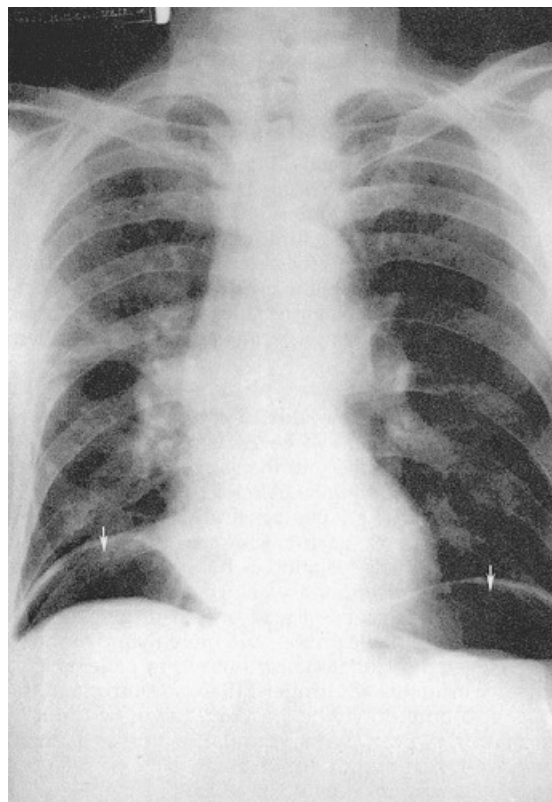

Figure 13-5 An upright posteroanterior chest radiograph often shows subdiaphragmatic air (*white arrows*) in patients with a perforated ulcer.

A patient presenting with a bleeding ulcer will report hematemesis, melena, or blood per rectum. Massive

bleeding can occur, and some patients may exhibit signs of early or late shock. Physical examination may reveal hypotension, tachycardia, pallor, mental status changes, and active bleeding. In such cases, volume resuscitation with crystalloid or whole blood is immediately instituted. Evaluation of any GI hemorrhage should focus on determining the site of bleeding. A nasogastric tube is placed, and gastric lavage performed. The presence of blood suggests an upper GI source. Endoscopy is confirmatory. Additionally, it allows characterization of the ulcer and determination of *H. pylori* status. Patients with bleeding ulcers should have serial hematocrits followed and coagulation parameters determined. Finally, blood type and crossmatch should be ready at all times.

Patients with gastric outlet obstruction resulting from chronic ulcer scarring will complain of inability to tolerate oral intake. In particular, they may report projectile vomiting of food shortly after eating, much like infants with pyloric stenosis (see Chapter 3, Pediatric Surgery In: Lawrence PF, Bell RM, Dayton MT, et al, eds. *Essentials of Surgical Specialties*. 3rd ed.). A history of weight loss is common. These patients often delay seeking medical attention. As a result, they suffer from varying degrees of dehydration. Physical examination may reveal upper abdominal fullness, decreased skin turgor, dry mucus membranes, or epigastric peristaltic waves. Evaluation should focus on assessing the extent of metabolic derangement. Electrolyte and creatinine levels are informative. Often, these patients develop a hypokalemic, hypochloremic metabolic alkalosis. In severe cases, they will have evidence of paradoxical aciduria as the distal renal tubules sacrifice hydrogen ions for potassium (see Chapter 3, section on Fluids and Electrolytes).

Finally, patients with intractable ulcers will have symptoms of persistent disease after adequate nonoperative therapy. Often, these individuals will have undergone multiple treatments for ulceration without relief or healing. Additionally, they may develop recurrence of disease after an apparently successful initial therapy. Fortunately, such patients are becoming less frequent. Physical examination in these patients mirrors findings seen in uncomplicated PUD. Intractability should alert the clinician to the possibility of rarer causes of ulceration (see section on Zollinger-Ellison Syndrome).

Treatment

The treatment of complicated PUD typically involves an initial stabilization phase. During this period, the patient is resuscitated and nonoperative therapies are instituted. Depending on a patient's complication and response to treatment, this phase can be definitive. Otherwise, the patient will require operative intervention. At the time of surgery, two objectives are key: (1) treatment of the complication and (2) performance of a definitive antisecretory procedure to minimize ulcer recurrence (discussed in the intractability section).

Perforation

A perforated ulcer is a surgical emergency. Patients undergo preparation for the operating room with fluid resuscitation and nasogastric decompression. At the time of surgical exploration, the site of perforation is sought. Typically, it involves an ulcer located on the anterior aspect of the duodenal bulb. Because of potent PPIs and success in treating *H. pylori*, acute surgical treatment of a perforation less often involves performing a definitive acid-reducing surgery. More commonly, oversewing the ulcer with buttressing with a tag of omentum (Graham patch) is performed, followed by intensive treatment with PPIs and antibiotics to eradicate *H. pylori*. Both open and laparoscopic repair of simple perforated duodenal ulcers have been described.

Complex perforated duodenal ulcers can be a therapeutic challenge. Large, friable ulcers are difficult to close. In such circumstances, a more extensive procedure is required. They focus on patching the opening or excluding it from the flow of GI contents. Adequate drainage of the duodenal region is essential.

In rare cases, patients with a perforated ulcer undergo nonoperative management. Typically, the patient is a clinically stable elderly individual with multiple medical problems who presents relatively late (12 or more hours) after the onset of symptoms. Because of the high operative risk, these patients are treated with nasogastric decompression, volume resuscitation, nothing by mouth, and serial abdominal examinations with blood laboratories. If the perforation has sealed off, they will improve and avoid operation. Clinical deterioration often mandates surgical intervention.

Hemorrhage

In patients who have upper GI hemorrhage, it is necessary to provide initial stabilization involving placement of at least two large-bore intravenous lines with volume resuscitation following Advanced Trauma Life Support guidelines. Nasogastric decompression, high-dose PPI therapy, and correction of coagulation abnormalities are also important interventions.

Hemorrhage is initially treated by upper endoscopy. Options include electrocautery, heater probe, or injection therapy. Using such techniques, most cases of bleeding are successfully treated. Endoscopic signs worrisome for risk of rebleeding include active hemorrhage at the time of endoscopy, a visible vessel in the ulcer crater, and fresh clot on the ulcer. With rebleeding, patients can undergo repeat endoscopy. Angiography and selective embolization are options in patients who have a very high operative risk.

Refractory bleeding requires surgical intervention. In general, a transfusion requirement of six or more units of blood over the first 12 hours is an indication for surgery. Elderly patients or those who are hemodynamically unstable may require operative therapy earlier than younger, more stable patients. Surgical therapy typically consists of ligation of the bleeding artery. In the case of a posterior duodenal ulcer, duodenotomy with three-point U-stitch fixation of the ulcer bed is necessary. In a type IV gastric ulcer, left gastric artery ligation may be necessary.

Gastric Outlet Obstruction

In patients with gastric outlet obstruction, the stomach is decompressed with a nasogastric tube for 5 or 6 days, or until it returns to near-normal size. During this time, the patient receives nothing by mouth, with intravenous administration of nutrition and fluids. Initial resuscitation should be with normal saline crystalloid solution to correct hypochloremic alkalosis and total parental nutrition to treat any malnutrition. Careful monitoring for electrolyte abnormalities is undertaken.

Most cases of gastric outlet obstruction require operative intervention because of the cicatricial scarring around the site of the ulcer. Such procedures require either removal of the obstruction or its bypass, typically with antrectomy and appropriate reconstruction. If not possible, a gastroenterostomy allows drainage of the stomach. An acid-reducing procedure is also necessary.

In some cases, the gastric outlet obstruction develops due to mucosal edema rather than scarring. The prolonged nasogastric decompression helps decrease the swelling and provides resolution of the obstruction. Endoscopy, however, is still required to characterize the extent of scarring, biopsy any suspicious lesions, and screen for *H. pylori*. Occasionally, such management obviates the need for operation.

Intractability

Patients with ulcers unresponsive to conventional medical management have intractable disease. They may require surgical intervention to decrease acid secretion. The surgeon can alter such secretion through interruption of the vagal neural pathway with or without removal of the gastrin-producing cells in the antrum.

The most straightforward approach to vagal interruption is by means of a truncal vagotomy. In this procedure, all vagal trunks at or above the esophageal hiatus of the diaphragm are completely transected. As a result, the entire parietal cell mass is denervated. Unfortunately, truncal vagotomy also denervates the antral pump, the pyloric sphincter mechanism, and most of the abdominal viscera. This denervation results in disruption of gastric motility, requiring a gastric drainage procedure to facilitate gastric emptying. Otherwise, gastric antral dilation occurs, stimulating gastrin release. The most common complementary drainage procedure is pyloroplasty, in which the pylorus is horizontally incised and then closed vertically (Figure 13-6). Various modifications of pyloroplasty, known by their eponyms, have evolved. If pyloroplasty is not possible, gastroenterostomy is an alternative. Many surgeons add distal gastrectomy (antrectomy) to the truncal vagotomy (Figure 13-7). Antrectomy augments the effect of vagotomy by removing the bulk of the gastrin-producing cells (G cells). Such an intervention addresses both the cephalic phase and the gastric phase of acid stimulation. Truncal vagotomy with antrectomy is associated with a lower recurrence rate than truncal vagotomy with pyloroplasty.

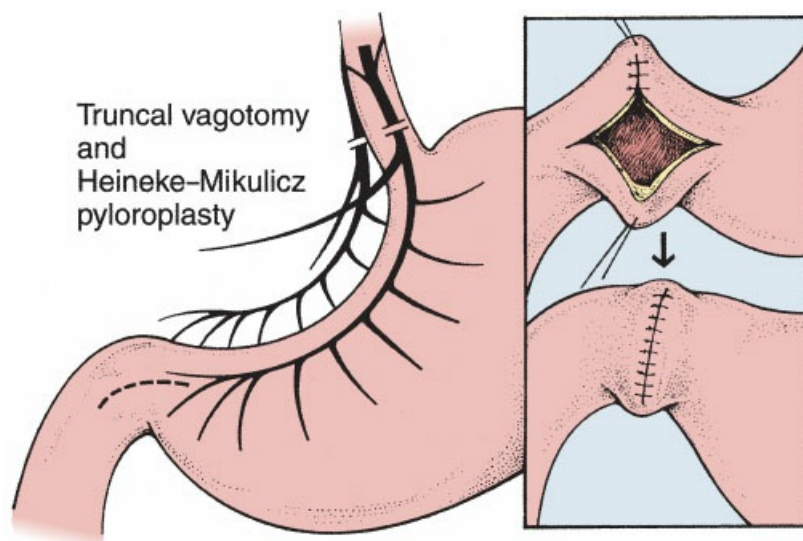

Figure 13-6 When the trunk of the vagus nerve is divided, a pyloroplasty is also performed to allow gastric emptying. The pyloroplasty is the most common type performed.

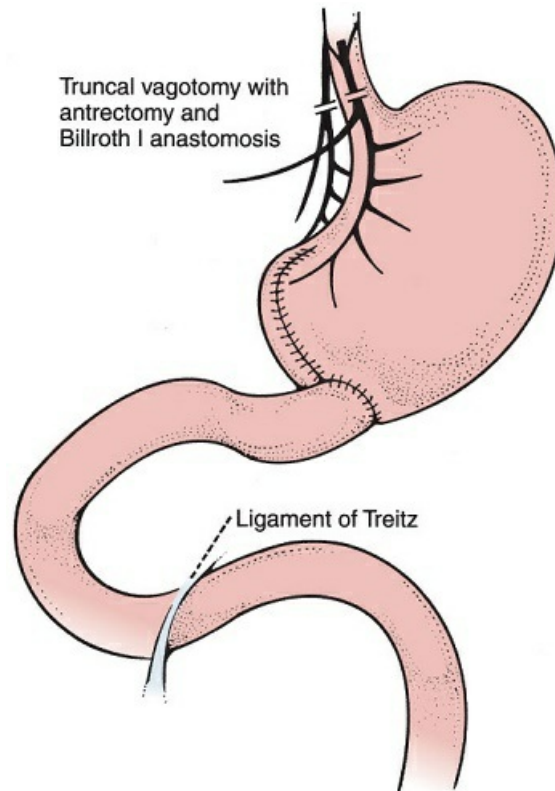

Figure 13-7 An antrectomy removes the distal portion of the stomach, where gastrin is produced. In addition, it removes the pylorus, thus allowing gastric emptying after vagotomy. In a Billroth I reconstruction, the duodenum is anastomosed to the stomach in continuity.

Selective vagotomy provides total denervation of the stomach, from above the crus of the diaphragm down to and including the pylorus (Figure 13-8). This procedure spares the parasympathetic innervation of the abdominal viscera. Like truncal vagotomy, however, it denervates the antral pump and pylorus, necessitating some type of drainage procedure. Most surgeons employ pyloroplasty. Advocates of this type of vagotomy claim that it more completely denervates the stomach compared to a truncal vagotomy. They also emphasize that the parasympathetic innervation to other abdominal organs (liver, gallbladder, pancreas, small intestine, and proximal colon) is spared. Finally, proponents note the similar frequency of postgastrectomy syndromes (see section on Postgastrectomy Syndromes) between the two forms of vagotomy.

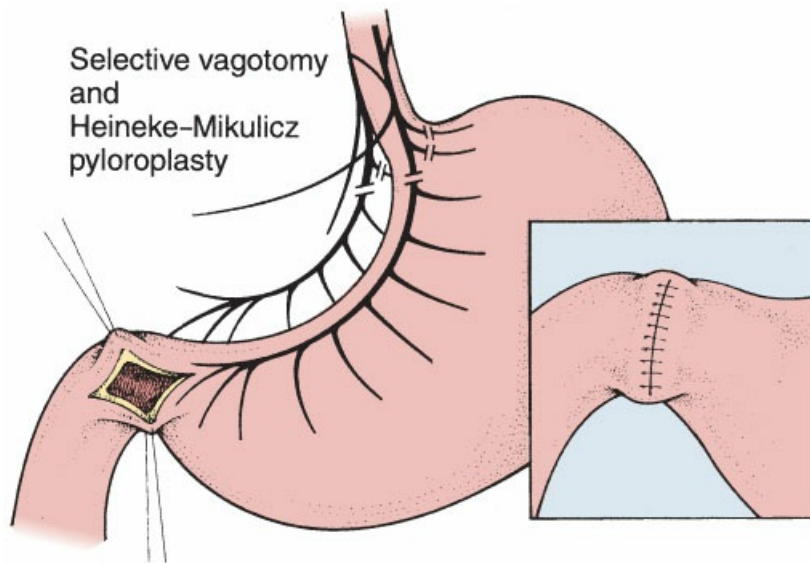

Figure 13-8 Because a selective vagotomy denervates the pylorus, a pyloroplasty is performed to allow gastric emptying.

Proximal gastric vagotomy, also known as parietal cell vagotomy or highly selective vagotomy, is another option (Figure 13-9). In this procedure, the vagus nerve is identified as it courses along the lesser curvature of the stomach. The branches innervating the parietal cell mass are then individually divided. Near the level of the antrum, the nerves forming the “crow’s foot” are preserved. This maneuver maintains the normal innervation and functioning of the antral pump and pyloric sphincter mechanisms, obviating the need for a drainage procedure. Patients with gastric outlet obstruction arising from PUD are not candidates for this procedure. Proximal gastric vagotomy has the lowest incidence of postgastrectomy syndromes. The ulcer recurrence rate is 10% to 15%, but the morbidity and mortality rates are relatively low. Patients with ulcer recurrence after proximal gastric vagotomy respond to therapy with antisecretory medications.

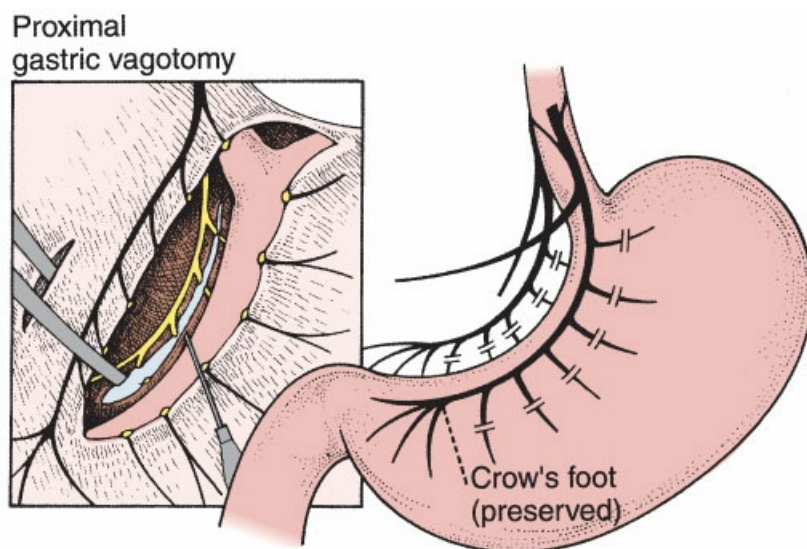

Figure 13-9 A proximal gastric vagotomy (highly selective vagotomy) denervates the acid-producing parietal cells without interfering with the antral pump or pylorus.

The decision about which procedure to perform on an individual patient is multifactorial: the age of the patient, the likelihood of ulcer recurrence, the severity of symptoms, and the patient's sex and weight all play a role. The procedures that have the highest cure rate (i.e., truncal vagotomy and antrectomy) also have the highest incidence of postgastrectomy side effects, such as dumping syndrome (Table 13-1).

TABLE 13-1 Relative Incidence of Recurrence and Operative Mortality Rate Expressed as Percentages

	Recurrence Rate (%)	Operative Mortality Rate (%)	Dumping		Afferent Loop Syndrome	Blind Loop Syndrome	Alkaline Reflux Gastritis	Metabolic Sequelae
			Early	Late				Late
Vagotomy/pyloroplasty	5–10	1–2	2+	2+	0	0	1+	1+
Vagotomy/antrectomy Billroth I	1–2	1–4	2+	2+	0	0	1+	1+
Vagotomy/antrectomy Billroth II	1–3	1–4	3+	3+	2+	2+	2+	2+
Selective vagotomy	5–10	1–2	2+	2+	0	0	0	1+
Proximal gastric vagotomy	10–15	1	0	0	0	0	0	0
Total gastrectomy	0	2–5	3+	2+	0	0	0	2+

These numbers are averages taken from the larger series published in the literature. The relative incidences of the postgastrectomy syndromes are expressed on a scale of 0 to 4+, with 0 indicating relative absence of symptoms and 4+ indicating frequent profound symptoms.

Likewise, procedures with the lowest cure rate have the lowest incidence of side effects. Therefore, the surgeon's responsibility is to select the procedure for each patient that is likely to be effective in treating the ulcer diathesis while minimizing the likelihood of side effects. It is possible to predict which patients are at high risk for postgastrectomy complications; young, thin women are particularly vulnerable. In these patients, it may be advantageous to avoid performing truncal vagotomy, especially with the availability of proximal gastric vagotomy, which is an excellent alternative.

Duodenal Polyps

Duodenal polyps typically arise as a part of an inherited familial disorder, such as the autosomal dominant syndrome familial adenomatous polyposis (FAP). Patients with FAP develop multiple adenomatous polyps in the colon and gastroduodenal region. Because of the possibility of malignant degeneration of these polyps, close monitoring is required. Most patients require early prophylactic removal of the colon. All patients need routine endoscopic surveillance of the stomach and duodenum with removal of any polyps. The presence of cancer or villous adenoma in a duodenal polyp requires surgical excision. Another important condition is Peutz-Jeghers syndrome (see section on Gastric Polyps).

MALIGNANT DUODENAL DISEASE

Zollinger-Ellison Syndrome

Although very rare, Zollinger-Ellison syndrome is perhaps the most well-known endocrine tumor disorder. It is the direct result of a gastrin-producing neoplasm (gastrinoma). The resultant hypergastrinemia causes near-maximal stimulation of the parietal cell mass. The constant secretion of HCl leads to the well-described clinical manifestations of the syndrome. Over two-thirds of these tumors are located in the gastrinoma triangle, an anatomic triangle whose apices include the junction of the cystic duct with the common bile duct, the junction of the second and third portion of the duodenum, and the neck of the pancreas.

Gastrinomas can occur sporadically or as part of an inherited familial disorder. A strong association exists with the multiple endocrine neoplasia type 1 (MEN-1) syndrome. Its clinical constellation includes pituitary adenomas, hyperparathyroidism, and pancreatic islet cell tumors (of which gastrinomas are the most common). Approximately 60% of all gastrinomas are malignant. Unfortunately, about half of the patients with the malignant variant of the disease die within 5 years of diagnosis. Because of its slow growth pattern, however, long-term survival up to 15 years can occur.

Clinical Presentation and Evaluation

A high degree of suspicion is necessary to identify patients with Zollinger-Ellison syndrome. Often, unusual clinical presentations suggest the diagnosis. One such manifestation is the patient complaining of ulcer-like symptoms with concomitant chronic or severe diarrhea. Additionally, patients may present with extremely virulent ulcer diathesis. In such cases, they will have multiple duodenal ulcers or ulceration in atypical locations (jejunum or ileum). Finally, patients may report a personal or family history of refractory PUD or endocrine disease.

Evaluation begins with a thorough history and physical examination focused on establishing the presence of any of the above-mentioned associations. In particular, a personal or family history of MEN-1 diseases is solicited. Diagnosis rests on establishing the presence of hypergastrinemia with hypersecretion of acid. A fasting serum gastrin level is therefore necessary. The patient must discontinue any PPIs for at least 1 week prior to testing. PPI use increases gastrin levels. The presence of elevated gastrin levels above 1,000 pg/mL is diagnostic. Abnormal values <1,000 pg/mL should prompt further confirmatory testing. The investigation of choice is the secretin stimulation test. In addition to being safe, it has a high specificity and sensitivity. Fasting serum gastrin levels are drawn at 2, 5, 10, 15, 30, 45, and 60 minutes after the intravenous infusion of secretin. Patients with Zollinger-Ellison syndrome demonstrate an elevation in the baseline gastrin value of ≥ 200 pg/mL. A gastric pH value of 2.5 or less confirms acid hypersecretion.

Once diagnosed, further evaluation of Zollinger-Ellison syndrome should focus on tumor localization and clinical staging. Commonly used imaging modalities include CT, magnetic resonance imaging, and ultrasonography. Somatostatin receptor scintigraphy and endoscopic ultrasound are also popular. These neoplasms are often quite small and, as a result, their preoperative localization can be quite difficult. A thorough search, however, is useful because knowing the site of the primary tumor helps with operative planning. The liver is the most common site for metastatic disease.

Finally, all patients with newly diagnosed Zollinger-Ellison syndrome should undergo some form of screening for MEN-1 syndrome. Although genetic testing is available, it requires thorough pretest counseling. A more straightforward screen is to obtain a serum calcium level. If it is elevated, a parathyroid hormone level should be determined. The presence of hyperparathyroidism is highly suggestive of concomitant MEN-1 (see

Chapter 19).

Treatment

Traditional therapy for Zollinger-Ellison syndrome involved total gastrectomy with esophageal anastomosis in an effort to treat the often-virulent ulcer diathesis. Although this procedure provided absolute protection from recurrent ulcer disease, it was associated with a high mortality. Additionally, significant aberrations in metabolism could occur. Pernicious anemia, malnutrition, and weight loss all occurred. Fortunately, advances in surgical and medical treatment of the disorder have made total gastrectomy a very rare intervention.

Because of these same advances, however, some controversy exists regarding current therapeutic interventions. Most experts now agree that patients with Zollinger-Ellison syndrome should start high-dose PPIs to lower the production of HCl. By doing so, they help prevent ulcer diathesis and improve the hypersecretory diarrhea. H₂-receptor antagonists have become second-line agents. Surgical exploration involves proximal gastric vagotomy and resection of tumor, if found. Cure is possible with successful removal of the neoplasm.

The role of surgery in patients having gastrinoma in association with MEN-1 is more controversial. If hyperparathyroidism is present, a parathyroidectomy helps to attenuate gastrin release. Because cure is rarer in patients with MEN-1, some experts do not recommend surgical exploration in patients without metastasis. Other specialists contend it is helpful, especially in the hands of experienced surgeons.

The presence of metastatic disease decreases survival. Some experts recommend surgical debulking. Other options include chemotherapy, hepatic embolization, and hormonal manipulation using long-acting synthetic analogues of somatostatin (octreotide). Octreotide suppresses the elevated gastrin concentrations, helping to slow tumor growth. All patients with metastatic disease, as well as those without definite resection at surgical exploration, require continued PPI therapy.

Adenocarcinoma of the Duodenum

The duodenum is the most common site for adenocarcinoma in the small bowel. Approximately two-thirds of these lesions are located in the second part of the duodenum, usually in the periampullary region. Fortunately, it is a rare disease because patients typically present late in its course. Symptoms can range from nonspecific abdominal pain with weight loss to those of intestinal or gastric outlet obstruction. Some patients will present with melena or hematochezia because of ulceration of the lesion. Physical examination often is unremarkable. Upper endoscopy with tissue biopsy provides the diagnosis. CT is helpful to determine evidence of local invasion or metastatic spread.

Patients with resectable disease should undergo surgical excision. For tumors in the first or second portion of the duodenum, pancreaticoduodenectomy is undertaken. An extended small bowel resection with duodenojejunostomy is an option for tumors limited to the third or fourth portion of the duodenum. Patients with unresectable disease or evidence of metastasis at the time of exploration should have a diverting gastroenterostomy. Postoperative radiation therapy may be helpful. In patients with positive lymph nodes, 5-year survival is below 15%.

POSTGASTRECTOMY COMPLICATIONS

Postgastrectomy Syndromes

The innervated intact stomach is a careful guardian of the GI tract. When the stomach is denervated, and especially when the pyloric mechanism is ablated, the exquisite control of gastric emptying is abolished. This change, in association with the anastomotic characteristics of many reconstructions, is the reason for most common postgastrectomy syndromes. Several reconstructions produce a defunctionalized limb of intestine or place the duodenum or jejunum at risk for obstruction or bacterial overgrowth. Others allow easy ingress of bile and duodenal secretions into the gastric pouch. These aberrations in normal anatomy produce the various postgastrectomy syndromes.

In the evaluation of a patient with a complicated postoperative course, an upper GI series may be performed. This series is used to document the extent of gastric resection and type of reconstruction, to determine the cause of vomiting (if present) and to assess gastric emptying and motility. Gastric emptying can also be defined more physiologically by administering a radionuclide-labeled meal followed by sequential imaging. Endoscopy, which allows direct visualization and biopsy, provides clues to the diagnosis.

Early Dumping Syndrome

Early dumping syndrome has a select set of symptoms that occur after the ingestion of food of high osmolality. This type of meal may contain a large quantity of simple and complex sugars (e.g., milk products). Approximately 15 minutes after the meal is ingested, the patient has anxiety, weakness, tachycardia, diaphoresis, and, frequently, palpitations (i.e., vasomotor symptoms). The patient may also describe feelings of extreme weakness and a desire to lie down. Crampy abdominal pain may also be present. Often borborygmi are present, and diarrhea can occur. Gradually, the symptoms clear.

The patient with early dumping has uncontrolled emptying of hypertonic fluid into the small intestine. Fluid moves rapidly from the intravascular space into the intraluminal space, producing acute intravascular volume depletion. As the simple sugars are absorbed and as dilution of the hypertonic solution occurs, symptoms gradually abate. Intravascular volume replenishes as fluid shifts from the intracellular space and is absorbed from the intestinal lumen. Fluid shifts, however, do not explain all of the symptoms associated with early dumping. The release of several hormonal substances, including serotonin, neurotensin, histamine, glucagon, vasoactive intestinal peptide, kinins, and others, is believed to contribute to the symptom complex. The use of a somatostatin analogue to block these hormonal substances may be of benefit to some patients.

Avoidance of hypertonic liquid meals, altering the volume of each meal, and ingesting some fat with each meal to slow gastric emptying are effective interventions. Liquids should be limited to before the meal or at least 30 minutes after the meal. Frequent small meals (i.e., 6 per day) are also encouraged. Although beta-blockers (e.g., 10 to 20 mg propranolol hydrochloride) taken 20 minutes before a meal were in the past recommended by some authors, their use has been superseded by somatostatin in treating early dumping. Often, its use occurs after a trial of acarbose (see section on Late Dumping Syndrome). In some patients with Billroth I or II anastomoses and recalcitrant symptoms, surgical construction of a Roux-en-Y gastrojejunostomy may be necessary. This procedure works by delaying gastric emptying.

Late Dumping Syndrome

As in early dumping, the patient suddenly has anxiety, diaphoresis, tachycardia, palpitations, weakness,

fatigue, and a desire to lie down. In late dumping, the symptoms usually begin within 3 hours after the meal. This variant of dumping is not associated with borborygmi or diarrhea. The physiologic explanation for late dumping involves rapid changes in serum glucose and insulin levels. After the meal, a large bolus of glucose-containing chyme presents itself to the mucosa of the small intestine. Glucose is absorbed much more rapidly than when the intact pylorus is present to meter gastric emptying. Extremely high serum glucose levels may occur shortly after the meal and may elicit a profound outpouring of insulin. The insulin response exceeds what is necessary to clear the glucose from the blood, and subsequently, hypoglycemia results. The symptoms in late dumping are the direct result of rapid fluctuations in serum glucose levels.

Nonoperative therapy for this syndrome includes the ingestion of a small snack 2 hours after meals. Crackers and peanut butter make an excellent supplement to abort or ameliorate the symptoms. Acarbose, an α -glucosidase hydrolase inhibitor, is now employed to treat symptoms of late dumping syndrome. Typically, its use follows failure of dietary modification. If aggressive nonoperative management is unsuccessful, then either conversion of the previous procedure to a Billroth I (if not already present) or construction of a Roux-en-Y gastrojejunostomy is appropriate. Table 13-2 summarizes the differences between early and late dumping syndromes.

TABLE 13-2 Comparison of Early versus Late Dumping Pathophysiology		
	Early Dumping	Late Dumping
Presentation	15–30 min after a hyperosmolar meal	1–3 hr following a hyperosmolar meal
Symptoms	Abdominal: nausea, vomiting, diarrhea, abdominal cramps Vasomotor: sweating, weakness, palpitations, dizziness	Vasomotor: sweating, weakness, palpitations, difficulty concentrating, hunger
Etiology	Rapid emptying of hyperosmolar contents into the small bowel causing osmotic shifts and release of vasoactive substances	Rapid change in serum glucose and insulin levels resulting in rapid decline in blood sugar levels (hypoglycemia)

Postvagotomy Diarrhea

Almost half the patients who undergo truncal vagotomy experience a change in bowel habits (i.e., increased frequency, more liquid consistency). In most cases, the symptoms improve or disappear with time. However, a small percentage of patients (<1%) have severe diarrhea that does not relent with time. These patients may experience diarrhea that is explosive in onset, does not have a correlation with meals, and occurs without warning. Causes of postvagotomy diarrhea include enhanced intestinal motility (vagal denervation), rapid gastric emptying, bile malabsorption, and bacterial overgrowth.

In most patients with postvagotomy diarrhea, fluid intake is restricted and the intake of foods that are low in fluid content is increased. Antidiarrheal/antimotility agents such as codeine, diphenoxylate hydrochloride, or loperamide may be of benefit. Cholestyramine, which binds bile salts, or somatostatin analogues may also be used. Antibiotics can treat bacterial overgrowth. If the postvagotomy diarrhea is severe or is refractory to medical management, a reversed 10-cm segment of jejunum is connected 100 cm distal to the ligament of Treitz. This procedure delays small bowel transit time but has many inherent problems.

Afferent Loop Obstruction

Afferent loop obstruction occurs only after gastrectomy with a Billroth II reconstruction. It is usually associated with a kink in the afferent limb adjacent to the anastomosis. Pancreatic and biliary secretions become trapped in the afferent limb, leading to distension. Symptoms usually include severe cramping abdominal pain that occurs immediately after the ingestion of a meal. Patients often characterize the pain as crushing. Within 45 minutes, the patient feels an abdominal rush that is associated with increased pain, followed by nausea and vomiting of a dark brown, bitter-tasting material that has the consistency of motor oil. These symptoms result from the spontaneous, forceful decompression of the obstructed limb. Classically, no food is present. The symptoms resolve with vomiting. These patients often have profound weight loss because they stop eating to prevent the pain. The best treatment is exploration of the abdomen and conversion of the Billroth II anastomosis to either a Roux-en-Y gastrojejunostomy or a Billroth I gastroduodenostomy.

Blind Loop Syndrome

Blind loop syndrome is more common after a Billroth II procedure than after a Roux-en-Y procedure. It also occurs in patients who underwent bypass of the small intestine secondary to radiation injury or morbid obesity (e.g., ileojejunal bypass). Blind loop syndrome is associated with bacterial overgrowth in the limb of intestine excluded from the flow of chyme. This excluded limb of intestine harbors bacteria that proliferate and interfere with folate and vitamin B₁₂ metabolism. A deficiency of vitamin B₁₂ leads to megaloblastic anemia. The bacterial overgrowth may cause deconjugation of bile salts and lead to steatorrhea. Patients often have diarrhea, weight loss, and weakness, and they are often anemic. A Schilling test using cobalamin bound to IF is often abnormal. Treatment consists of orally administered, broad-spectrum antibiotics that cover both aerobic and anaerobic bacteria (e.g., tetracycline). After successful therapy, a repeat Schilling test will be normal. Unfortunately, regrowth of bacteria can occur. As a result, antibiotic therapy is often only a temporizing step. Many of these patients require conversion to a Billroth I gastroduodenostomy.

Alkaline Reflux Gastritis

Alkaline reflux gastritis occurs in patients in whom duodenal, pancreatic, and biliary contents reflux into the denervated stomach. These patients have weakness, weight loss, persistent nausea, and epigastric abdominal pain that often radiates to the back. In addition, they are often anemic. Upper endoscopy will reveal an edematous, bile-stained gastric epithelium that is atrophic and erythematous. Mucosal biopsies are taken away from the anastomosis. They demonstrate inflammatory changes with a characteristic corkscrew appearance of submucosal blood vessels. Nuclear scintigraphy will often demonstrate delayed gastric emptying.

Although a variety of medical regimens can treat alkaline reflux gastritis (e.g., oral ingestion of cholestyramine, antacids, H₂ blockers, or metoclopramide), none is uniformly satisfactory. Surgical correction consists of diverting the duodenal contents away from the stomach with a long-limb Roux-en-Y gastrojejunostomy. The minimum distance between the gastrojejunostomy and the entry point of the biliopancreatic limb draining the digestive juices into the intestine is 40 cm (18 inches). Such a reconstruction is effective therapy in most patients.

Marginal and Recurrent Ulcer Disease

Marginal ulcers develop on the jejunal side of a gastrojejunostomy anastomosis. Their etiology is usually

ischemia, but smoking can contribute. Patients may present with abdominal pain during eating as well as nausea and vomiting. Upper endoscopy reveals an ulcer on the jejunal side no more than 2 cm distal to the anastomosis. Conservative management is first-line therapy. It includes discontinuing tobacco use and initiation of a PPI. In severe cases, patients may require nothing by mouth and total parental nutrition to promote healing through bowel rest and nutritional supplementation. If the ulcer is recalcitrant to medical management, surgical revision of the anastomosis is required.

Recurrent ulcer disease following surgical intervention in benign PUD is most commonly due to incomplete vagotomy. Often, the posterior vagal trunk or a branch of the right posterior nerve (criminal nerve of Grassi) is the culprit. Each operation has its accepted recurrence rate. Truncal vagotomy with antrectomy has one of the lowest rates at around 2%. Proximal gastric vagotomy has the highest at approximately 12%. Traditionally, confirmation of an incomplete vagotomy occurred via the Hollander test, in which gastric acid output was measured after creating an insulin-induced hypoglycemia in the patient. Sham feeding replaced this rather dangerous diagnostic procedure. Currently, the preferred modality is upper endoscopy. Congo red administration during the procedure demonstrates areas of pH drop in the gastric mucosa after the administration of an acid secretagogue (pentagastrin). Such regions have intact vagal innervation. Treatment options include long-term PPIs versus reoperative vagotomy.

For patients with recurrent ulceration and verified complete vagotomy, a more thorough evaluation is required. In particular, a search for an endocrine etiology, such as a family history of MEN-1, is undertaken. Determination of calcium and parathyroid hormone levels can reveal hyperparathyroidism. Gastrin levels help to rule out the presence of a gastrinoma. Therapy should follow guidelines described in the section on Zollinger-Ellison Syndrome.

Gastric Atony

Many gastric reconstructions result in the denervation of the stomach and ablation of the pylorus. As a result, alteration of gastric motility occurs. Rapid emptying of liquids is common and can result in both early and late dumping syndrome (see above). Additionally, delayed emptying of solids due to gastric atony can occur. Over half of all patients with a Roux-en-Y gastrojejunostomy demonstrate substantial delays in gastric emptying on ^{99m}Tc -labeled egg albumin scintigraphy. Only about half of these patients with delayed emptying, however, exhibit any symptoms. Frequently, such symptoms will improve with time and not require intervention. Conservative management includes small meals throughout the course of the day and avoidance of tobacco and alcohol. If medication is required, promotility agents such as metoclopramide or erythromycin may be beneficial.

Metabolic Disturbances

Although a variety of metabolic abnormalities can arise after gastric resection, anemias are the most common. Vitamin B₁₂ or folate deficiency from decreased absorption can lead to megaloblastic anemia in up to 20% of patients. Treatment involves appropriate supplementation. Iron deficiency secondary to altered absorption or chronic blood loss can produce a microcytic anemia in as many as 50%. Iron replacement therapy is often required. In the case of chronic bleeding, identification and treatment of the source (often reflux gastritis) is undertaken.

Altered bowel function is common following gastric reconstructions. Approximately one in four patients

has frequent, loose stools postoperatively (see Table 13-3 for medications to treat postgastrectomy syndromes). The increased intestinal transit can have detrimental side effects. If rapid enough, steatorrhea can develop. Calcium and magnesium can chelate to the intestinal fats, leading to decreased absorption with resultant osteomalacia. Supplemental calcium as well as bisphosphonates can prevent such bone loss.

TABLE 13-3 Useful Medications Related to Postgastrectomy Syndromes

Medication	Action	Indication	Dosage
Acarbose	α -Glucosidase hydrolase inhibitor	Late dumping syndrome	50–100 mg po TID
Cholestyramine	Bile salt binding agent	Postvagotomy diarrhea; alkaline reflux gastritis	1 packet daily to start
Somatostatin	Secretory inhibitor	Postvagotomy diarrhea; dumping syndrome	Long-acting form—20 mg IM monthly
Metoclopramide	Promotility agent	Gastric atony	10 mg po 30 min before each meal and at bedtime
Sucralfate	GI protectant	Marginal ulcer; alkaline reflux gastritis	1 g po QID
Diphenoxylate hydrochloride	Antidiarrheal agent	Postvagotomy diarrhea	5 mg po QID
Loperamide	Antidiarrheal agent	Postvagotomy diarrhea	4 mg followed by 2 mg po after each unformed stool; not to exceed 16 mg/d.

po, orally; QID, four times daily; TID, three times daily.

SURGICAL TREATMENT OF OBESITY

Obesity

With well over half the U.S. population overweight and nearly one-third obese, weight and its effect on health have become important topics of research and concern. Obesity is a chronic disease of excess adipose tissue having multiple etiologies: genetic, environmental, behavioral, and neurohormonal. Myriad obesity-related diseases are responsible for early mortality and billions of dollars in health care expenditures. Bariatric surgery, also known as weight loss surgery, is the only effective and sustainable treatment option for those who are morbidly obese. As a result, it has experienced a rapid rise in use over the last decade.

Obesity is the result of an imbalance in energy homeostasis. Energy homeostasis is the steady-state balance between energy intake and energy expenditure, and humans have evolved multiple mechanisms to maintain energy homeostasis. A positive caloric accumulation leads to the storage of excess energy as fat. This positive balance can be due to either increased energy intake or decreased energy expenditure. A mere 10 kcal/day (one saltine cracker) of extra energy can result in a 1-lb weight gain over the course of a year. Both genetic and environmental influences are responsible for the development of obesity. For example, energy intake may increase secondary to altered appetite regulation, which is a genetic influence, or secondary to greater food availability, which is an environmental cause. Likewise, low energy expenditure can result from a

genetically determined low body metabolism or from an environmentally related sedentary lifestyle. Such a plethora of potential sources for weight gain emphasize the multifactorial nature of obesity. An understanding of the classification, evaluation, and treatment of obese patients is essential for providing quality care to this often-marginalized group of people.

Physiology of Appetite Regulation

Appetite regulation has become an area of intense research over the last decade, increasing our understanding of energy homeostasis. The hypothalamus, stomach, and adipocyte all play important roles in this complex process (Figure 13-10). Release of the hormone ghrelin from gastric oxyntic cells triggers food intake. This compound stimulates the release of neuropeptides in the “hunger center” of the hypothalamus, increasing caloric consumption. To signal adequate caloric load, the adipocyte releases the hormone leptin, which activates the “satiety center” of the hypothalamus and results in decreased food intake.

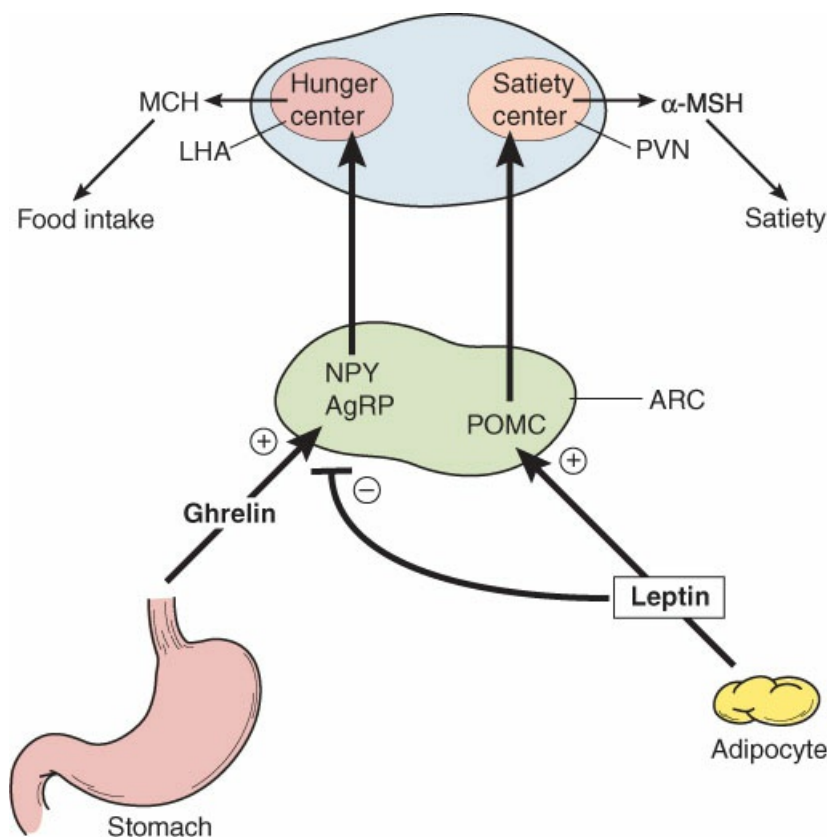

Figure 13-10 Hormonal axis controlling energy homeostasis. Ghrelin and leptin activate first-order neurons in the arcuate nucleus (ARC) of the hypothalamus, leading to stimulation of the hunger and satiety centers. AgRP, agouti-related protein; α-MSH, α-melanocyte-stimulating hormone; LHA, lateral hypothalamic area; MCH, melanin-concentrating hormone; NPY, neuropeptide Y; POMC, proopiomelanocortin; PVN, paraventricular nucleus.

The stomach, adipocyte, and hypothalamus, therefore, constitute an intricate hormonal axis that helps to control energy homeostasis via regulation of appetite. Defects within this axis can lead to energy imbalance with important metabolic consequences. For example, leptin receptor deficiency results in loss of the satiety signal and the development of obesity. Likewise, ghrelin overproduction contributes to the hyperphagia and

obesity seen in patients with Prader-Willi syndrome.

Classification of Obesity

Obesity is a medical condition in which excess body fat has accumulated to the extent that it may have a negative effect on health. Its determination is typically in terms of anthropometric measures, primarily body mass index (BMI), a rough population-level indicator of body fat. BMI has been used by the World Health Organization as the standard for assessing obesity for over 30 years, and it is calculated by dividing an individual's weight in kilograms by the square of his or her height in meters:

$$\text{BMI} = \text{weight (kg)} / [\text{height (m)}]^2$$

BMI calculations are quick and can identify patients with increased morbidity and mortality. However, BMI does not take into account factors such as muscularity, frame size, or bone density. BMI can be particularly inaccurate for those who are fit and have a high muscle mass. These patients will weigh more and have a high BMI even though they probably have a normal body fat percentage. Multiple techniques exist to measure total body fat. Each, however, has its drawbacks, making none ideal. Hydrostatic weighing, in which an individual is immersed in water, is very accurate but costly and cumbersome. Anthropometry comparing skinfold thickness is easier, but very operator dependent. Bioelectrical impedance analysis provides a useful indirect measurement by determination of resting energy expenditure. However, it requires overnight fasting.

Using BMI, various weight categories reflecting total body fat exist (Table 13-4). Even though very helpful, the BMI can occasionally overestimate (as in body builders) or underestimate (as in the elderly) total body fat. The classification system based on BMI provides the basis by which individuals receive treatment for being overweight and obese. Two groups of people are candidates for surgical intervention: those having a BMI between 35 and 40 with concomitant significant comorbid conditions such as diabetes or hypertension and those with a BMI of 40 or more (no concomitant condition required).

TABLE 13-4 Weight Classification and Risk of Illness Based on BMI

BMI Range	Weight Classification	Risk of Illness
<18.5	Underweight	Increased
18.5–24.9	Ideal weight	Normal
25.0–29.9	Overweight	Increased
30.0–39.9	Obese	High/very high
40.0 or greater	Severely obese	Extremely high

Adapted with permission from Bessesen DH, Kushner R. Evaluation and Management of Obesity. Philadelphia, PA: Hanley and Belfus, Inc; 2002.

Obesity Management

Morbidly obese patients may come to medical attention because of poor quality of life, problems with self-image, or the desire to prevent or reduce medical conditions associated with obesity. These comorbidities may stem from the metabolic changes related to excess fat, namely insulin resistance, atherosclerosis, dyslipidemia,

vein thrombosis, and cholelithiasis, or from the physical strains that obesity places on the body, namely, sleep apnea, degenerative joint disease, GI reflux disease, and urinary stress incontinence. Additionally, some disorders have a combined metabolic and physical etiology, such as hypertension, infertility, psychosocial illnesses, and heart failure.

According to a 1991 National Institutes of Health (NIH) consensus conference on GI surgery for severe obesity, adult patients are candidates for surgery if they meet BMI criteria for clinically severe obesity, have failed attempts at diet and exercise, are motivated and well informed, and are free of significant psychological disease. In addition, the expected benefits of an operation must outweigh the risks. Since then, many data have validated these candidacy criteria, and others are emerging in support of extending indications for bariatric surgery to include carefully selected patients with BMI below 35 kg/m² or age <18 years.

There are no absolute contraindications to bariatric surgery. Relative contraindications include severe heart failure, unstable coronary artery disease, end-stage lung disease, active cancer diagnosis or treatment, cirrhosis with portal hypertension, uncontrolled drug or alcohol dependency, and severely impaired intellectual capacity.

Preoperative preparation is similar for all bariatric procedures. The components include determining a patient's indications for surgery, identifying issues that may interfere with the success of the surgery, and assessing and treating comorbid diseases. The typical assessment includes psychological testing, nutrition evaluation, and medical assessment.

Patients referred for bariatric surgery are more likely than the overall population to have psychopathology such as depression, generalized anxiety disorder, somatization, social phobia, obsessive-compulsive disorder, substance abuse, binge-eating disorder, and posttraumatic stress disorder. Most bariatric programs, therefore, require psychological evaluation before allowing a bariatric procedure. An extensive assessment performed by a mental health professional will allow appropriate therapy for poorly controlled psychological conditions and will identify any history of physical or mental abuse that might interfere with postsurgical recovery and adaptation.

Preoperative nutritional counseling should include assessment of actual and required caloric intake, screening for detrimental eating habits, and education regarding required postoperative dietary changes. Sometimes, a preoperative very-low-calorie diet is prescribed to reduce liver volume to improve access for a minimally invasive bariatric approach. In association, a fitness evaluation is useful to determine baseline level of function and to provide education and resources about a postoperative exercise program.

Medical assessment includes a thorough history and a physical examination with systematic review to rule out treatable endocrine causes of obesity and to identify comorbidities that may complicate the surgery. Routine studies include baseline nutritional measures, as well as cardiovascular assessment by electrocardiogram and possible stress test to identify occult coronary artery disease. Respiratory evaluation may include chest x-ray, blood gas, and pulmonary function tests, with specific attention to the possibility of obesity hypoventilation syndrome (daytime hypercapnia). Optimization of medical conditions prior to surgical intervention requires a multidisciplinary approach.

Treatment

Managing overweight and obese patients requires a variety of skills of various health care practitioners

(physicians, nutritionists, registered dietitians, psychologists, and exercise physiologists) working as a multidisciplinary team to help patients learn to make the changes they need over the long term. In 1998, the NIH developed guidelines on the Identification, Evaluation, and Treatment of Overweight and Obesity based on BMI for appropriate weight loss interventions (Table 13-5). These criteria help health care workers in determining the best weight loss approach for a person of any given size. Treatment for overweight and obese people falls into three broad categories: behavior modification (diet and exercise), pharmacotherapy, and surgical intervention. All three therapies are able to induce a degree of weight loss, although variable. Only bariatric surgery, however, has been successful in helping people lose a significant amount of weight without regain.

TABLE 13-5 National Institutes of Health Guidelines for Treatment of Overweight and Obesity

BMI Range	Behavior Modification	Pharmacotherapy	Surgery
25.0–26.9	Yes ^a	No	No
27.0–29.9	Yes ^a	Yes ^a	No
30.0–34.9	Yes	Yes	No
35.0–39.9	Yes	Yes	Yes ^a
40 or more	Yes	Yes	Yes

^aComorbidities present.

BMI, body mass index.

Adapted from National Institutes of Health. Clinical Guidelines on the Identification, Evaluation, and Treatment of Overweight and Obesity in Adults. Bethesda, MD: National Heart, Lung, and Blood Institute; September 1998. NIH Publication 98-4083.

Behavioral Modification

Behavioral treatment is a critical part of a comprehensive obesity treatment program and occurs in conjunction with a dietary modification treatment plan. The goal of behavioral treatment is to help patients change maladaptive eating behaviors that lead to obesity. Various components of behavioral modification can include self-monitoring of intake, control of emotional eating, stimulus control strategies, problem solving, and relapse prevention. Self-monitoring is the cornerstone of successful behavior therapy. Obese individuals often underestimate their food intake, and this treatment teaches patients how to read a food label and accurately record what they ate, how much they ate, and what the total calories were. Data have shown that individuals who record their daily intake lose more weight than those who do not record their daily intake. Stimulus control strategies provide techniques that help patients control their environment. For example, patients learn to stock their homes with healthier food options, keep a reminder on the refrigerator door to exercise, and refrain from eating while doing other activities such as watching television. Lastly, relapse prevention is an important part of behavioral therapy that gives patients long-term tools that they can use to help get back on track.

Dietary Intervention

The 1998 NIH guidelines recommend dietary modification for any patient who is obese and for those individuals who are overweight with comorbid conditions. Two main forms of modification exist: reduction in

energy intake (diet) and augmentation in energy expenditure (exercise). Dietary modification is an effective means of inducing weight loss.

Unlike decreasing energy intake, increasing energy expenditure is much less effective in causing weight loss. It results in minimal reductions, both alone and in combination with dietary restriction. Typical recommendations suggest increasing activity to reach an energy expenditure of 1,000 kcal/week. It is very effective when combined with strength training in preventing weight regain after successful loss because of its role in long-term weight maintenance.

Although often effective over the short term, behavior and dietary modifications fail to result in long-term successes. Maintaining a dietary restriction or structured exercise protocol can be difficult, and people often lapse. Rebound weight gain, in which all the lost weight returns plus additional pounds, is common. Unfortunately, few individuals who lose weight by behavior modification are able to keep it off.

Pharmacotherapy

Pharmacotherapy can enhance weight loss in selected obese patients and should only have a role as part of a comprehensive weight management program that includes behavior therapy, diet, and physical activity. However, effective use of weight loss medications requires long-term therapy and monitoring. Currently, the FDA has approved six antiobesity medications:

- Phentermine
- Orlistat
- A fixed dose of phentermine and topiramate ER
- Lorcaserin
- A fixed dose of naltrexone SR and bupropion SR
- Liraglutide

Phentermine, approved in 1959, is the most commonly prescribed antiobesity medication.

Surgical Intervention

Surgery remains the only proven modality effective in inducing and maintaining weight loss and in reducing lifetime obesity-related morbidities and mortality. In 1991, an NIH Consensus Development Conference established criteria by which patients undergo consideration for operative treatment of obesity: individuals with a BMI of 40 kg/m² or greater and individuals with a BMI of 35 to 40 kg/m² with significant obesity-related comorbidity. These guidelines have served as the basis for subsequent societal and organizational recommendations related to weight loss surgery. In addition to the previously mentioned BMI thresholds reiterated in the 1998 NIH guidelines, potential surgical candidates must have failed at nonoperative attempts at weight loss. They also must be psychologically stable and willing to follow postoperative diet instructions. Finally, they must not have any medical (i.e., endocrine) cause for their obesity.

Bariatric procedures induce weight loss by decreasing energy intake. Three mechanisms are responsible for this decrease (Table 13-6). Laparoscopic procedures are the most common, because they decrease the rate of wound infection and incisional hernia formation. Rates of all procedures continue to increase annually (Figure 13-11).

TABLE 13-6 Types of Weight Reduction Surgery

Restrictive Procedures
Adjustable gastric banding
Sleeve gastrectomy
Malabsorptive Procedures
Biliopancreatic diversion
Biliopancreatic diversion with duodenal switch
Combination of Malabsorption and Restriction
Roux-en-Y gastric bypass

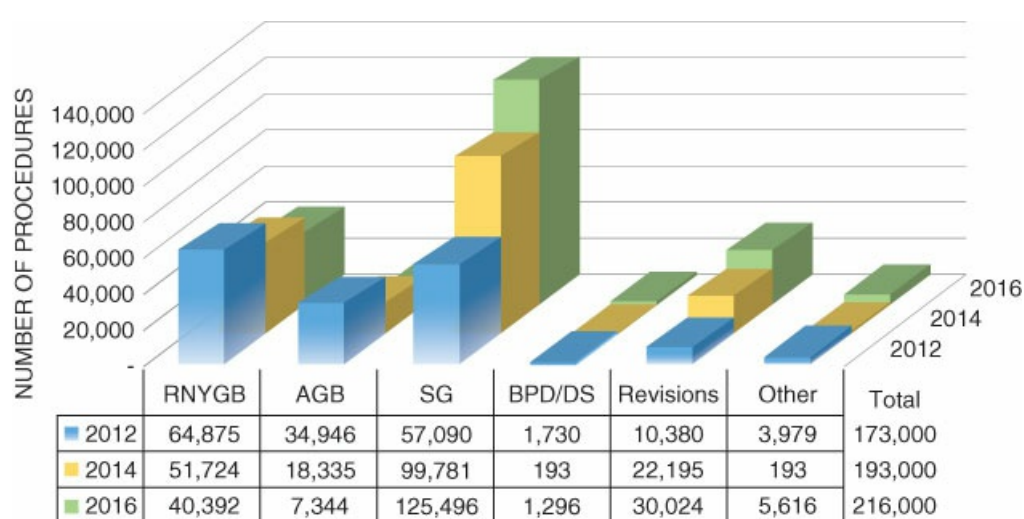

Figure 13-11 Estimate of the number of bariatric procedures performed in the United States, 2012 to 2016. AGB, adjustable gastric banding; BPD/DS, biliopancreatic diversion with duodenal switch; RNYGB, Roux-en-Y gastric bypass; SG, sleeve gastrectomy.

Currently, the four most common bariatric operations in the United States are sleeve gastrectomy (SG), Roux-en-Y gastric bypass (RNYGB), adjustable gastric banding (AGB), and biliopancreatic diversion with duodenal switch (BPD/DS).

SG is currently the most common operative intervention, recently having surpassed RNYGB, for morbid obesity in the United States. It is a restrictive procedure, in which the surgeon removes approximately 85% of the stomach laparoscopically so that the stomach takes the shape of a tube or “sleeve” (see stomach in Figure 13-12). This procedure is not reversible. Unlike many other forms of bariatric surgery, the pylorus and stomach innervation remain intact. SG results in excellent weight loss and comorbidity reduction that exceeds or is comparable to that of other accepted bariatric procedures. Weight loss average in the first 2 years is from 60% to 75% of excess body weight (EBW). Long-term data are limited, but the 5- and 10-year follow-up data have demonstrated the durability and safety of the SG procedure.

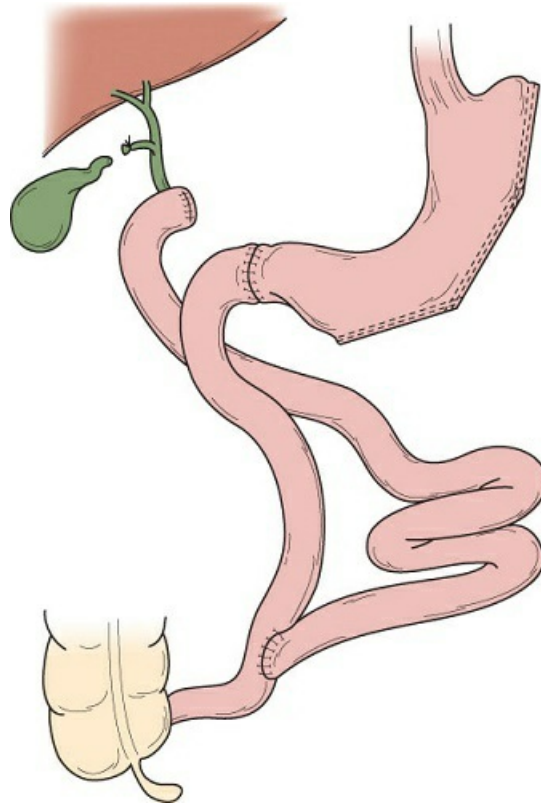

Figure 13-12 Biliopancreatic diversion with or without duodenal switch (BPD/DS). In a BPD/DS, the stomach is reduced in size, the gallbladder is removed, the proximal duodenum is divided and reanastomosed to more distal small bowel, and a short common channel is created via a jejunoileostomy. Weight loss is predominantly secondary to malabsorption, and complications related to malnutrition are more frequent in the procedure.

RNYGB remains the gold standard of weight loss procedures, although the SG might replace it in the near future. Important features include the creation of a small proximal gastric pouch with a Roux-en-Y gastrojejunostomy (Figure 13-13). The pouch is created by transecting the stomach. The Roux limb measures from 75 to 150 cm in length. Weight loss averages from 60% to 80% EBW within 2 years. Nutritional problems tend to be less severe than those of BPD or BPD/DS. Evidence of long-term weight loss of 60% EBW up to 15 years after the procedure exists.

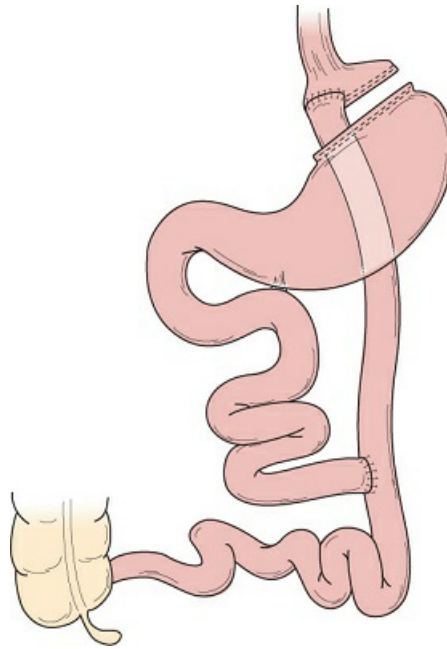

Figure 13-13 Roux-en-Y gastric bypass (RNYGB). In a gastric bypass, the stomach is transected unevenly, creating a small proximal pouch. A Roux-en-Y gastrojejunostomy is then created. Weight loss occurs because of decreased food intake as well as some malabsorption. Gastric bypass is currently the most common bariatric procedure performed in the United States.

AGB has decreased in popularity in the last few years. The reason behind this decline is the variability of weight loss and complications of the band requiring removal. Key aspects of this procedure include creation of a proximal gastric pouch using an inflatable band and placement of an access port (Figure 13-14). The pars flaccida technique creates a posterior gastric tunnel from the lesser curve to the angle of His. The band is then positioned and secured via imbrication of its anterior aspect, by suturing the distal fundus to the proximal gastric pouch. The port rests on the abdominal muscle fascia. Adjustments of the band occur via instillation of a sterile solution percutaneously through the access port. Without fluoroscopic guidance, adjustments should consist of incremental increases in the band size to avoid overfilling it. Patients with the adjustable band lose from 20% to 55% EBW over the first few years.

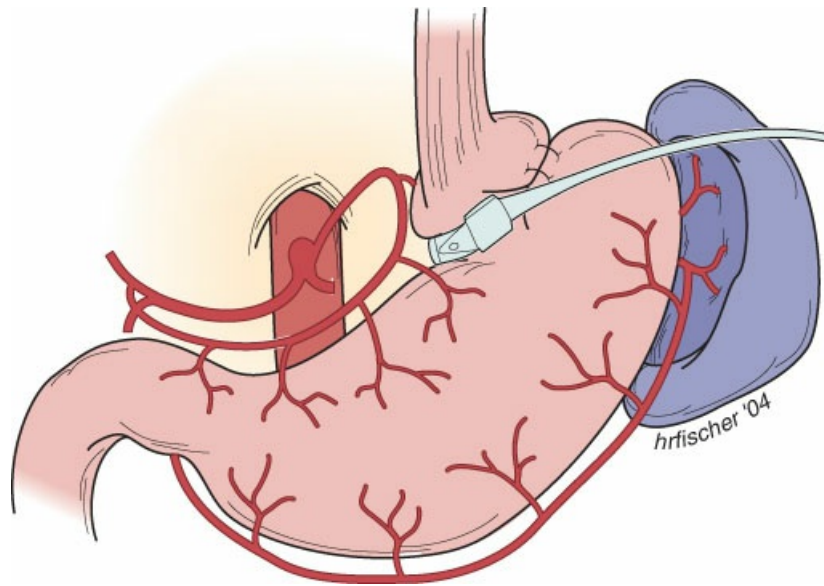

Figure 13-14 Adjustable gastric banding (AGB). An inflatable band is placed around the proximal portion of the stomach, creating a small pouch and restricting food intake. The stoma size into the distal stomach can be adjusted by inflating or deflating the band.

Biliopancreatic diversion with or without duodenal switch (BPD and BPD/DS) is a more complex procedure. BPD is a subtotal gastrectomy with a very distal Roux-en-Y reconstruction. BPD/DS involves making a tubular stomach pouch (similar to SG), duodenal transection with duodenojejunostomy creation, and very distal jejunioileostomy (see Figure 13-12). Unlike the other procedures, there is a significant amount of small bowel that is bypassed, and this results in a decrease of absorption of calories and nutrients. Both operations can result in 70% to 90% EBW loss within the first few years, but nutritional problems can be severe. Given the higher risk of complications including mortality when compared to other procedures, the BPD and BPD/DS have not enjoyed the same popularity as other bariatric procedures in the United States.

Complications of Bariatric Operations

Given the dramatic increase in bariatric surgical procedures, surgical and nonsurgical practitioners alike encounter patients with a history of bariatric surgery. Knowledge of the common complications of bariatric surgery is essential in the evaluation and treatment of such patients. Such complications occur early, that is, occurring perioperatively or before the patient is discharged from the hospital, or late, that is, occurring after the patient has been discharged (Table 13-7). Late complications may occur within weeks of surgery or may take years to develop. Furthermore, each type of bariatric procedure has its own unique complications, in addition to the complications common to all surgical procedures, such as bleeding and infection.

TABLE 13-7 Comparison of Early versus Late Complications for the Three Most Common Bariatric Procedures

Early Complications	Late Complications
Anastomotic leak ^{a,c}	Nutritional disturbances ^{a,b,c}

Deep venous thrombosis and pulmonary emboli ^{a,b,c}	Marginal ulcers and anastomotic strictures ^{a,c}
Bleeding ^{a,b,c}	Internal hernia ^a
Infection ^{a,b,c}	Afferent limb syndrome ^a
Splenic or visceral injury ^{a,b,c}	Cholelithiasis ^{a,b,c} Band slippage ^b Esophageal dilation ^{a,b} Band erosion ^b

^aRoux-en-Y gastric bypass.

^bAdjustable gastric band.

^cSleeve gastrectomy.

Early Complications

Anastomotic Leak

Anastomotic leak occurs in procedures that require a staple line or anastomosis. They can occur in between 1% and 5% of patients undergoing an SG, gastric bypass, or BPD/DS. Although intraoperative testing of the anastomosis may reduce this risk, it remains one of the most common complications. The gastrojejunostomy is the most common site of leak in a gastric bypass, and the staple line near the GE junction is the most common site for the SG. Classic signs and symptoms of peritonitis may not be present or may be difficult to recognize in the obese patient. Abdominal pain, unexplained tachycardia, tachypnea, and hypoxia should raise suspicion of a leak. Abnormal output from a drain placed at the anastomosis at the time of surgery is also highly suggestive. Prompt imaging with an upper GI series or abdominal CT with oral contrast can lead to the diagnosis. Conservative management with intravenous antibiotics, percutaneous drainage (endoscopic stent for sleeve leaks), and parenteral nutrition in the hemodynamically stable patient is an option. If this is unsuccessful, or if the patient is clinically unstable, immediate operative exploration, drainage, and repair (if possible) are undertaken.

Postoperative Bleeding

Postoperative bleeding is a serious early complication (1% to 5%) following gastric bypass. There are two types of postoperative hemorrhage noted to occur following RNYGB. The first is bleeding into the abdominal cavity (intra-abdominal), possibly from staple lines at the gastrojejunostomy, the gastric pouch, the jejunojunctionostomy, or the excluded stomach. The second source of bleeding is intraluminal at the aforementioned sites. Sometimes, if a drain is in place, it can help distinguish between the two types. Patients with hemorrhage may present with tachycardia, a drop in the hemoglobin level, hematemesis, or melena. Patients with substantial postoperative hemorrhage that occurs in the first few hours after surgery require operative exploration. In some cases, the diagnosis occurs after 24 hours, and if the patient is hemodynamically stable, nonoperative management is an option. Postoperative bleeding after an SG occurs less frequently than the gastric bypass (0.5%) and is mostly the type of bleeding that occurs in the abdominal cavity.

Late Complications

Nutritional Disturbances

Not surprisingly, the therapeutic nutrient restriction imposed by bariatric surgery may also lead to significant nutritional deficiencies. Such disturbances are more likely to occur in patients undergoing malabsorptive procedures, such as RNYGB, than in restrictive procedures, such as gastric banding. Bariatric surgical patients should consume extra protein (60 to 80 g) on a daily basis to ensure that the metabolic demands of the body are met, but patients who do not adhere to the regimen may develop protein energy malnutrition. Additionally, various vitamin and mineral deficiencies can occur. Of these, iron, vitamin B₁₂, folic acid, thiamine, calcium, and vitamin D deficiency are the most important. Iron deficiency is the most common; it develops in up to 50% of gastric bypass patients. The gastric pouch produces only a very small amount of acid and therefore absorbs less iron. Also, the duodenum, a major location for iron and calcium absorption, is bypassed. Patients with preexisting iron deficiency and menstruating women should take 65 mg of elemental iron daily, plus vitamin C, which improves absorption. Vitamin B₁₂ deficiency is the next most common; it can produce neurologic symptoms and megaloblastic anemia. In gastric bypass, the distal stomach is isolated from the food stream, preventing IF from combining with vitamin B₁₂ to permit absorption in the ileum. For this reason, gastric bypass patients are routinely administered intramuscular or sublingual vitamin B₁₂. Thiamine deficiency often presents with neuropathic symptoms, and daily thiamine supplementation, usually in the form of a multivitamin, is important. Calcium absorption decreases in bypass patients, and routine calcium and vitamin D supplementation is necessary to avoid osteoporosis and osteomalacia.

Because of the potential to develop serious nutritional disturbances, bariatric patients require lifelong follow-up. Such care usually involves yearly office visits to review adherence to dietary recommendations and measurement of vitamins A, B₁₂, D, and E; thiamine; folate; calcium; and prealbumin.

Marginal Ulcer

An ulcer occurring on the jejunal side of the gastrojejunostomy is termed a marginal ulcer. Such ulcers result from impaired perfusion of the jejunal mucosa because of interruption of the blood supply by the staple line at the anastomosis. Smoking and the use of NSAIDs or steroids such as prednisone may also contribute. Marginal ulcers may occur as early as several weeks, or as late as 1 year postoperatively. Patients present with abdominal pain, upper GI bleeding, nausea, and vomiting. Patients may lose weight because of fear of eating, as food may worsen the symptoms. Upper endoscopy provides the diagnosis, and treatment consists of protection of the GI mucosa with PPIs and sucralfate. Total bowel rest with parenteral nutrition is sometimes necessary. If the ulcer is recalcitrant to conservative management, revision of the gastrojejunostomy may be necessary.

Stricture

With a bypass, strictures occur at the gastrojejunal anastomosis (the top connection of the small bowel to the gastric pouch). Sleeve patients can have a stricture anywhere along the length of the stapled stomach. A stricture will occur within the first 3 months after surgery. Generally, a patient will complain of not being able to advance their diet beyond liquids. They may have frequent vomiting episodes or night-time regurgitation/reflux. Upper endoscopy is the diagnostic procedure of choice. If a stricture is present, pneumatic balloon dilation opens the affected region in gastric bypass and SG. Multiple dilations are sometimes necessary.

Internal Hernia

Reconfiguration of the small intestine in gastric bypass necessitates the creation of openings in the mesentery. These defects, which can number two or three depending on the technique, may permit herniation of colon or small bowel, with resultant partial or complete obstruction. The presenting symptoms are those of intestinal obstruction, namely, postprandial abdominal pain, nausea, and vomiting. Because the herniation may occur intermittently, symptoms may come and go. A high index of suspicion for the presence of internal hernias in these patients leads to the proper diagnosis. Surgical exploration is required, rather than managing it conservatively as a partial small bowel obstruction. Frequently, these patients undergo small bowel series and/or CT. These images may be normal in a large percentage of cases, and therefore diagnostic laparoscopy is necessary to diagnose and repair the defect (Figure 13-15).

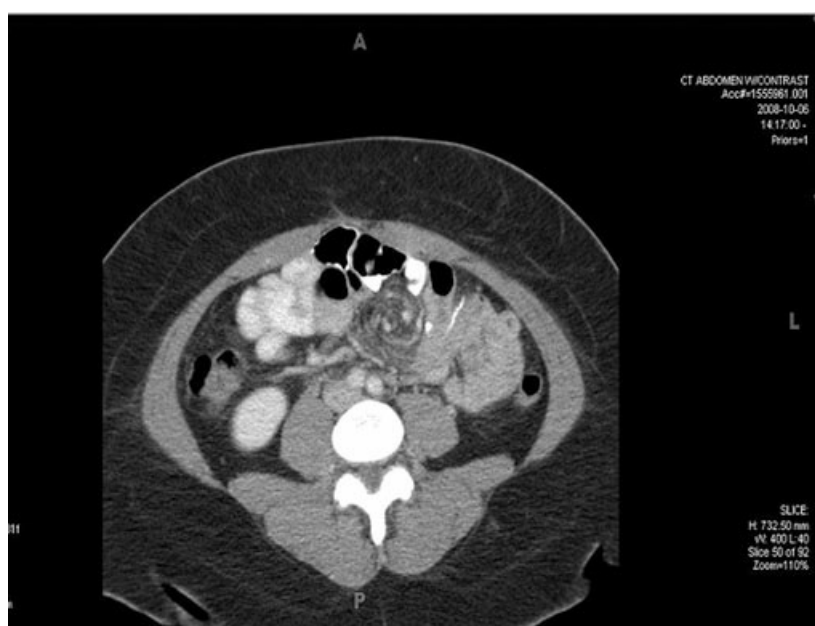

Figure 13-15 Computed tomography scan demonstrating an internal hernia following gastric bypass. Note the swirling of the mesenteric fat.

Biliopancreatic Limb Obstruction

Obstruction of the biliopancreatic limb may occur because of inflammation at the jejunojejunostomy. This complication occurs within a month after operation and results in the accumulation of bile and pancreatic secretions in the afferent limb and gastric remnant. Patients complain of abdominal pain, nausea, and nonbilious vomiting. Decompression of the gastric remnant via placement of a percutaneous gastrostomy tube provides relief, and the tube remains until after the inflammation subsides and the jejunojejunostomy reopens (Figures 13-16 and 13-17).



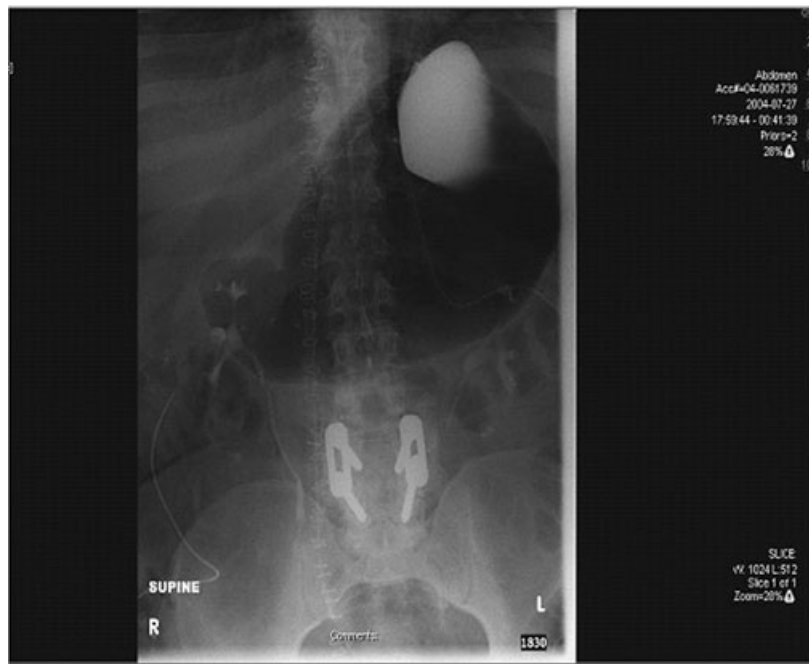

Figure 13-16 Abdominal x-ray of biliopancreatic limb obstruction following gastric bypass. Note the distended stomach remnant.

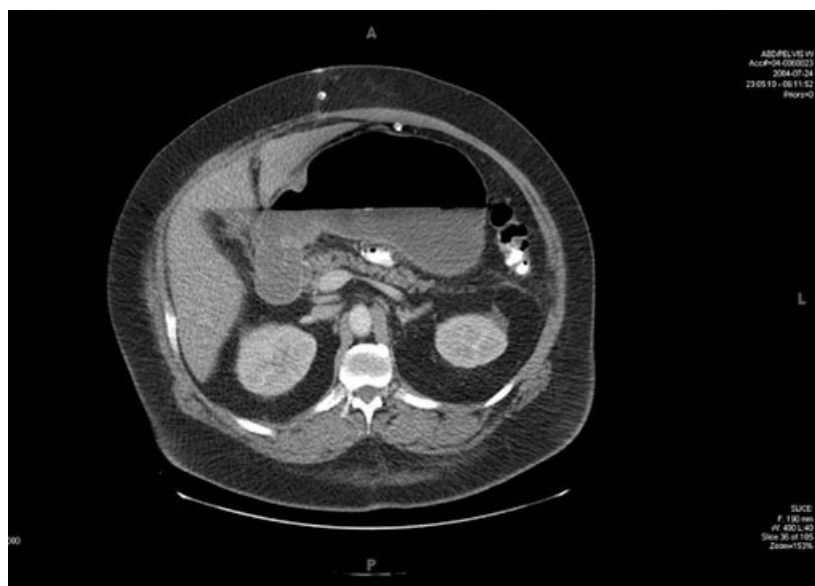

Figure 13-17 Abdominal computed tomography of biliopancreatic limb obstruction after gastric bypass. Note the distended gastric remnant filled with air and fluid.

Cholelithiasis

About a third of obese patients will develop cholelithiasis during the rapid weight loss following gastric bypass surgery. The risk is lower with restrictive procedures. This statistic has led to the routine administration of ursodeoxycholic acid, 300 mg twice daily, for 6 months postoperatively. This medication decreases the risk of developing cholelithiasis to around 2%. Side effects include diarrhea, dyspepsia, and abdominal pain. Although screening for gallstones with ultrasound is not performed for all patients, some surgeons will perform cholecystectomy at the time of initial operation if patients have known preexisting cholelithiasis or

symptoms of biliary colic.

For a list of useful medications related to bariatric surgery complications, see Table 13-8.

TABLE 13-8 Useful Medications Related to Bariatric Surgery Complications

Medication	Action	Indication	Dosage
Heparin	Antithrombin III inhibitor	DVT/PE	Heparin nomogram used in most hospitals for therapy; 5,000 units subQ TID for prophylaxis
Low-molecular-weight heparin/enoxaparin	Antithrombin III inhibitor	DVT/PE	1 mg/kg subQ BID for therapy; 40 mg subQ daily or BID for prophylaxis
Rivaroxaban	Factor Xa inhibitor	DVT/PE	15 mg po BID × 3 wk then 20 mg po daily for therapy
Warfarin	Vitamin K–dependent protein inhibitor	DVT/PE	Dosage varies depending on patient factors; international normalized ratio goal of 2–3
Ursodeoxycholic acid	Gallstone formation inhibitor	Gallstones	300 mg po BID for prophylaxis

BID, twice daily; DVT, deep vein thrombosis; PE, pulmonary embolism; po, orally; subQ, subcutaneously; TID, three times daily.

Adjustable Gastric Band Complications

Gastric band complications include band slippage and erosion. Slippage of the band, which usually occurs as a late complication, results in movement of the distal stomach through the band with formation of an enlarged proximal pouch. Food can become lodged in this region, causing nausea and vomiting. Additionally, patients may develop reflux symptoms. In severe cases, gastric outlet obstruction occurs and the stomach can become strangulated. Overtightening of the gastric band can lead to dilation of the distal esophagus. Diagnosis of these complications is obtained with upper GI radiographs, which can show proximal dilation, poor movement of contrast, and improper orientation of the band (Figures 13-18 and 13-19). Initial treatment includes complete deflation of the band. Occasionally, the prolapse or dilation will resolve, and the band can be slowly reinflated. Operative reduction of a prolapse with band repositioning or replacement is often necessary (Figure 13-20).



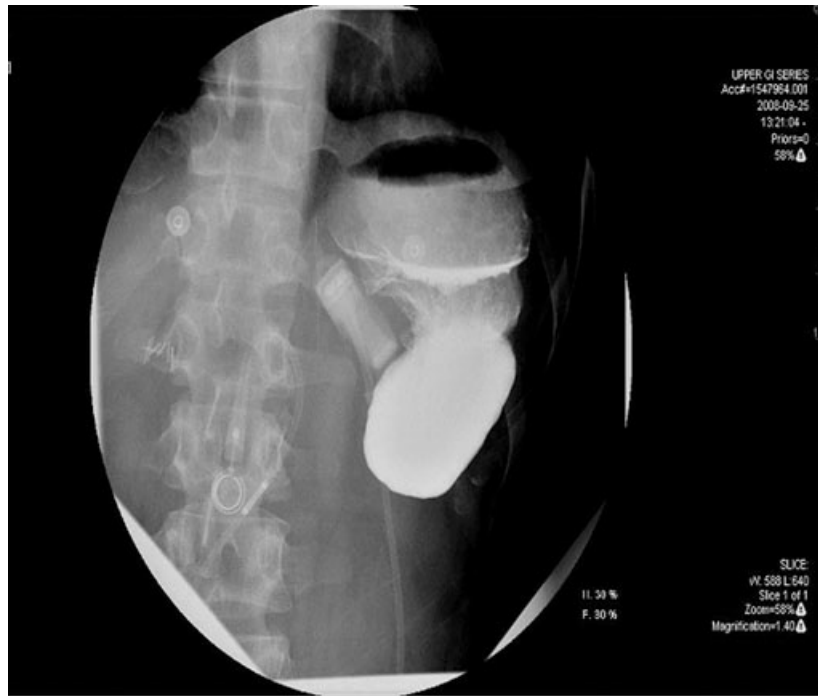

Figure 13-18 Upper gastrointestinal series demonstrating slippage of adjustable gastric band. Note the dilated proximal pouch, failure of contrast passage into the distal stomach, and downward orientation of the band.



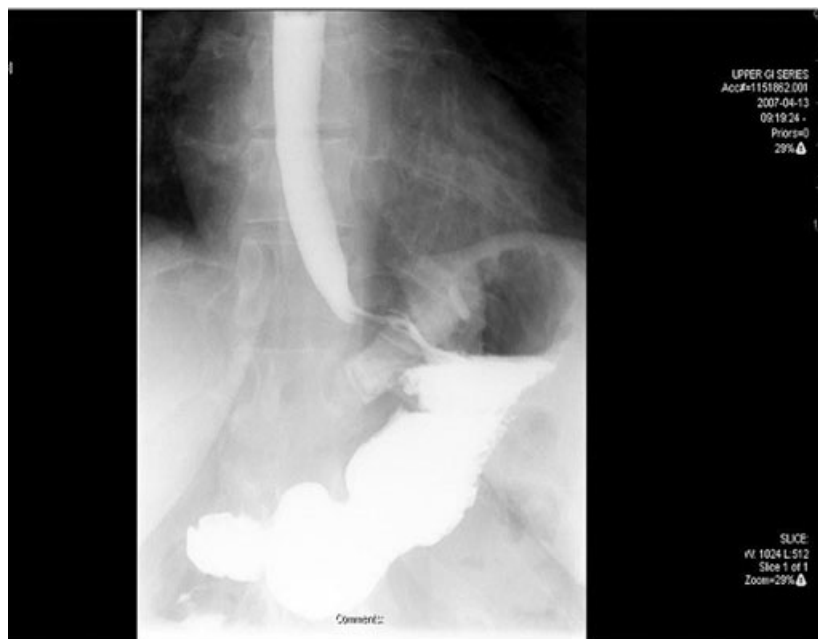

Figure 13-19 Upper gastrointestinal series demonstrating normal orientation of adjustable gastric band. Note the difference compared to Figure 13-17.

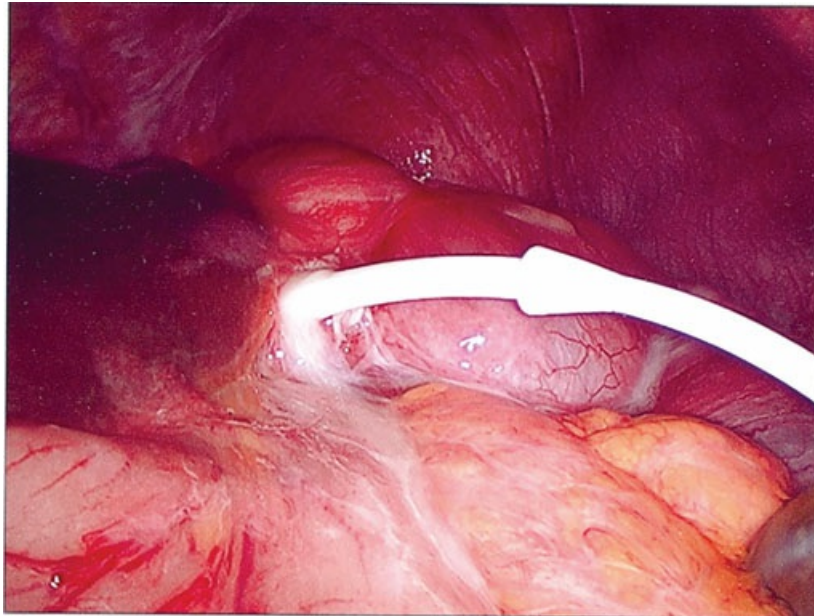

Figure 13-20 Intraoperative photo of an acutely dilated proximal gastric pouch secondary to slippage of the adjustable band.

Band erosion into the stomach is a relatively rare (about 1%) long-term complication. Patients will present months to years after operation. Some may notice loss of restriction with eating. Others will suddenly develop an infection or fluid collection at their port site. Contrast swallow study usually provides the diagnosis. Endoscopy is confirmatory (Figure 13-21). Patients with erosion usually require operative exploration, removal of the adjustable band, and closure of any openings. Occasionally, the eroded band can be retrieved using upper endoscopy. Because of the numerous late complications and failure to lose weight, many bands have been removed and patients have undergone a second bariatric procedure such as a gastric bypass or SG.

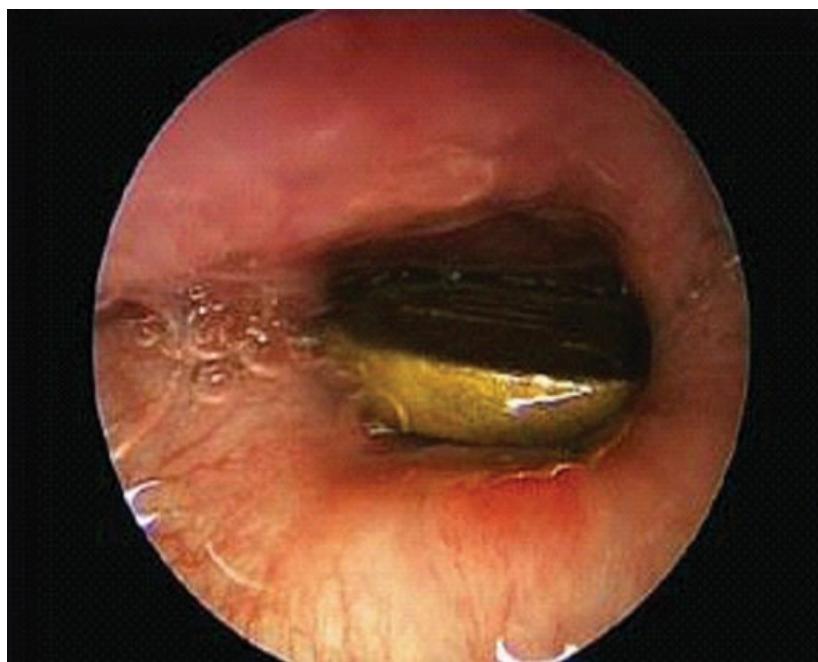

Figure 13-21 Upper endoscopy demonstrating erosion of adjustable gastric band into stomach.

Benefits of Bariatric Operations

Surgical treatment of obesity ameliorates comorbid conditions, reduces mortality, and ultimately decreases health care costs. In a meta-analysis of 22,094 patients, weight loss surgery resolved diabetes in 76% of patients; eliminated hypertension in 61.7%; eliminated obstructive sleep apnea in 85.7%; and decreased high cholesterol levels in more than 70% of patients. Similarly, other authors reported an absolute mortality reduction of 5% when comparing 1,035 patients who underwent weight loss surgery with 5,746 matched controls in a 5-year follow-up. Weight loss of as little as 10% reduced hypertension, hypercholesterolemia, and type II diabetes; decreased the expected lifetime incidence of heart disease and stroke; and increased life expectancy. Most recently, the Swedish obese subjects study found a 28% reduction in the adjusted overall mortality rate in the surgical group compared with conventionally treated controls.

SUGGESTED READINGS

- Ajani JA, D'Amico TA, Almhanna K, et al. Gastric cancer clinical practice guidelines in oncology. *J Natl ComprCancNetw*. 2016;14:1286–1312.
- Laine L. Clinical practice. Upper gastrointestinal bleeding due to peptic ulcer. *N Engl J Med*. 2016;374(24):2367–2376.
- Peterli R, Wölnerhanssen BK, Peters T, et al. Effect of laparoscopic sleeve gastrectomy vs laparoscopic Roux-en-Y gastric bypass on weight loss in patients with morbid obesity: the SM-BOSS Randomized Clinical Trial. *JAMA*. 2018;319(3):255–265.
- Stabler SP. Clinical practice. Vitamin B12 deficiency. *N Engl J Med*. 2013;368(2):149–160.
- Wernick B, Jansen M, Noria S, et al. Essential bariatric emergencies for the acute care surgeon. *Eur J Trauma Emerg Surg*. 2016;42(5):571–584.

Sample Questions

Questions

Choose the best answer for the question.

1. A 46-year-old man is advised to undergo operative therapy for an intractable duodenal ulcer. The ulcer has persisted despite maximum medical therapy in the absence of *H. pylori* and hypergastrinemia, and the planned procedure will include a truncal vagotomy. How will the loss of vagal innervation effect gastric physiology and function in this patient?
 - A. Vagotomy will lead to an increase in gastric peristalsis and a decrease in gastric emptying time.
 - B. The parasympathetic response to the sight, smell, or thought of food will be blunted during the cephalic phase of acid stimulation, and acid secretion will be reduced.
 - C. Norepinephrine-mediated parietal cell stimulation will be increased, thereby increasing acid secretion.
 - D. Vagotomy reduces the sensory response to pain from mucosal ulceration and has no effect on acid secretion.

- E. Release of serum peptides during the intestinal phase of gastric acid production will be enhanced.
2. A 57-year-old woman presents with upper abdominal pain and is found to have a benign gastric ulcer on upper GI endoscopy. A test for *H. pylori* returns a positive result. How does the presence of *H. pylori* lead to ulceration of the gastric mucosa?
- A. The inflammatory response to *H. pylori* stimulates gastrin production and an increase in acid secretion.
- B. *H. pylori* blocks the release of secretin in the duodenum and thereby reduces the suppression of acid secretion by the gastric mucosa.
- C. *H. pylori* infection disrupts the mucosal barrier and thus allows diffusion of ions and pepsin into the cells, resulting in caustic injury and digestion.
- D. *H. pylori* organisms produce HCl in response to food and the excess acid production lowers gastric pH to pathologic levels.
- E. *H. pylori* toxin production stimulates the release of secretin in the duodenum through the breakdown of fatty acids.
3. In a 48-year-old patient 6 years post-upper GI surgery, now presenting with megaloblastic anemia, which of the following operative procedures was most likely performed?
- A. A laparoscopic antireflux operation
- B. Parietal cell vagotomy
- C. Total gastrectomy
- D. Truncal vagotomy and antrectomy
- E. Truncal vagotomy and pyloroplasty
4. A 41-year-old male smoker with a long history of duodenal PUD presents with life-threatening upper GI bleeding. Emergent endoscopy shows the sole site of hemorrhage to be posterior in the duodenal bulb. Which artery is most likely the source of bleeding?
- A. Gastroduodenal artery
- B. Left gastric artery
- C. Right gastroepiploic artery
- D. Short gastric arteries
- E. Superior mesenteric artery
5. You are referred a 65-year-old male with epigastric pain. The pain began a month prior and has gotten progressively worse. It is intermittent and is made worse by eating. He has lost 15 lb. He gets minimal relief from 400 mg of Ibuprofen, which he takes four times daily for chronic neck pain. He has been taking an over-the-counter PPI as needed. He has no nausea, diarrhea, or constipation. Basic lab tests are normal. You perform EGD and find a 1-cm ulcer along the lesser curvature of the stomach just above the antrum. The margins are flat. A biopsy reveals benign findings. A urease test is negative for *H. pylori*. What is your next most appropriate step?

- A. Order an abdominal and pelvic CT scan
- B. Reduce ibuprofen to 200 mg prn for neck pain
- C. Perform laparotomy with wedge excision of the ulcer
- D. Schedule an EGD in 6 weeks
- E. Order a serum gastrin level

Answers and Explanations

1. Answer: B

Efferent activity proceeds from the hypothalamus to the stomach via the vagus nerve. Ach release by the vagus has three actions: (1) Ach directly stimulates the parietal cell, directly resulting in the release of HCl; (2) Ach indirectly stimulates acid secretion by activating antral cells that produce gastrin-releasing protein, which promotes gastrin secretion from antral G cells; and (3) Ach can stimulate the ECL cells to release histamine, which subsequently stimulates gastric acid secretion through H₂-receptor stimulation.

Surgical division of the vagal nerves supplying the parietal cell mass blunts this parasympathetic response, decreasing acid secretion.

Parasympathetic innervation of the antrum and pylorus stimulates peristalsis and is necessary for normal gastric emptying. Ach is the neurotransmitter released by vagal stimulation, and it causes both direct and indirect parietal cell acid production.

The vagus nerves have no role in pain sensation related to mucosal ulceration, and the release of serum peptides during the intestinal phase is controlled and mediated by luminal activity, biliary salts, and fatty acids. For more information on this topic, please see the section on Mechanisms of Acid Stimulation.

2. Answer: C

Gastric mucus is a mucopolysaccharide that attaches to the luminal surface of the gastric mucosa, creating a protective mucous gel barrier that impedes diffusion of ions and molecules such as pepsin into the cells. When this mechanism is not functioning adequately, as seen in *H. pylori* infection, damage to the mucosa can occur, and gastritis or gastric ulcers can result.

H. pylori does not have a direct effect on gastrin secretion or acid production by parietal cells and the organism does not produce HCl. Secretin release is stimulated by the presence of food and acid in the duodenum and by biliary salts and fatty acids. For more information on this topic, see the section on Mechanisms of Acid Suppression and Mucosal Protection.

3. Answer: C

Total gastrectomy includes removal of the entire parietal cell mass. It is the parietal cell that produces IF, a glycoprotein necessary for the absorption of vitamin B₁₂. In the absence of IF, there will be a deficiency of B₁₂ absorption despite adequate oral intake of the nutrient and this can result in megaloblastic anemia and its ensuing complications.

None of the other options affects the parietal cell mass, the production of IF, or the absorption of

vitamin B₁₂, which must be complexed to IF to be absorbed in the terminal ileum. For more information on this topic, please see the section on Metabolic Disturbances.

4. Answer: A

The gastroduodenal artery is the first branch of the hepatic artery proper. It courses immediately posterior to the duodenal bulb and divides into the superior pancreaticoduodenal arcades. A duodenal ulcer that penetrates through the posterior wall of the duodenal bulb does so in the vicinity of the gastroduodenal artery. For more information on this topic, please see the section on Duodenum.

5. Answer: C

The risk of gastric cancer in gastric ulcers can approach 4%. Because false-negative biopsy results are possible, serial biopsies are required until the ulcer has healed or until a positive report is obtained. Surgery is appropriate later for definitive diagnosis and treatment if the ulcer fails to heal. Imaging for the possibility of a possible malignancy is premature. Gastrin levels are not helpful in guiding treatment in these patients. For more information on this topic, please see the section on Complicated Peptic Ulcer Disease.

Small Intestine and Appendix

John D. Mellinger, Demetri J. Merianos, Megan M. Rapp, and Tyr O. Wilbanks

Diseases of the small intestine and appendix constitute some of the most common surgical emergencies. Acute appendicitis, mechanical small bowel obstruction (SBO), paralytic ileus, and Crohn's disease are particularly frequent problems encountered in the care of the patient with abdominal complaints. In normal settings, the small bowel is an amazingly prolific organ with regard to its physiology, having digestive, nutritional, immunologic, and endocrine functions. Alteration of these functions by disease and iatrogenic intervention can have profound implications for patient management.

DISEASES OF THE SMALL INTESTINE

Small Bowel Obstruction

The most frequent indication for surgery on the small intestine is SBO. With obstruction, the lumen of the small intestine is blocked, causing the small bowel effluent to back up, resulting in abdominal distension, nausea, and vomiting. SBOs are classified as complete, in which no effluent can pass through the point of obstruction, or partial, if there is some passage of small bowel contents. Bowel necrosis can be caused by either direct compromise of the mesentery (such as volvulus) or increased intraluminal pressure, decreasing bowel wall perfusion. A closed loop obstruction refers to a type of complete obstruction in which a portion of small intestine is obstructed both proximally and distally. A closed loop obstruction is at high risk for strangulation and requires immediate surgical attention.

Etiology of SBO

Extrinsic Causes

The most common causes of SBO are extrinsic to the small bowel itself. In industrialized nations, postsurgical adhesions, or scar tissue, are the most frequent cause of SBO. Adhesions are thought to be caused by disruption of the mesothelium, or serosa, followed by fibrinocoagulative and inflammatory processes, resulting in a conjoining of adjacent surfaces. Adhesions are present in at least two-thirds of patients who have undergone prior intraperitoneal surgery and in more than 90% of patients who have had two or more prior intra-abdominal operations, with laparoscopic procedures causing an estimated 80% fewer adhesions than open procedures. These adhesions can cause kinking or constriction of the small intestine, resulting in an

obstruction of the bowel lumen. Overall, 3% to 9% of patients who have had prior abdominal surgery will subsequently have symptoms of SBO. Postsurgical, adhesive SBO thus constitutes a significant public health problem in industrialized countries. Adhesions may less frequently be the cause of obstruction during or following acute inflammatory illnesses of the peritoneal organs managed without surgery, such as acute diverticulitis, cholecystitis, appendicitis, pelvic inflammatory disease, or endometriosis.

In areas of the world where abdominal surgery is uncommon, hernia, usually inguinal or umbilical, is the most common cause of SBO. Under these circumstances, a loop of small intestine protrudes through a defect in the abdominal wall and becomes entrapped, or incarcerated, in the hernia sac. The kinking of the intestine at the neck of the hernia creates the bowel obstruction. If rapidly identified, the bowel can be pushed back, or reduced, into the abdominal cavity, alleviating the bowel obstruction. However, if the bowel is not rapidly reduced, then swelling of the bowel wall and distention of the bowel lumen will occur. Soon, even with pressure, the bowel cannot be returned into the abdominal cavity. The hernia is then considered irreducible and the bowel obstruction persists. Frequently, an irreducible hernia has a very narrow neck, which also obstructs the blood flow to the obstructed segment, resulting in strangulation of the affected bowel. Persistent strangulation eventually leads to intestinal necrosis. Therefore, to prevent this dreaded complication, a SBO caused by an irreducible hernia is considered a surgical emergency, requiring immediate operative intervention. A hernia in which only the antimesenteric portion of the small bowel is entrapped, or a so-called Richter's hernia, may present as an irreducible mass without bowel obstruction, because the lumen is not completely compromised with persisting patency along the mesenteric aspect. Rarely, SBO can be caused by internal hernias related to mesenteric defects or recesses in an area where the bowel transfers from a retroperitoneal to an intraperitoneal location (e.g., paraduodenal). Because obstructed small bowel within an internal hernia is also at high risk for strangulation, urgent surgical intervention is indicated. A modern clinical example of this is an internal hernia that develops after a laparoscopic gastric bypass. After this procedure, small mesenteric defects can be created through which small bowel can herniate, causing obstruction and potentially strangulation. Obstructions in this scenario, therefore, require prompt surgical intervention because delays can prove catastrophic.

Cancer that has metastasized to the peritoneum, or carcinomatosis, is another common cause of extrinsic SBO. Metastatic peritoneal implants, commonly from ovarian or colon cancer, may compress the small bowel lumen, causing an intestinal obstruction. Unfortunately, this process is often multifocal and therefore may be incurable, but palliative management to relieve the obstruction remains appropriate even in such settings.

Other less common causes of extrinsic SBOs include volvulus and superior mesenteric artery (SMA) syndrome. Volvulus, which is the twisting of the small bowel, usually on its mesentery, may occur because of postsurgical adhesive fixation of the bowel or as a function of congenital malrotation or bands. A closed loop of the intestine results, causing the obstruction. Because this twisting often involves the mesentery, a suspected small bowel volvulus is at high risk for strangulation and requires immediate attention (Figure 14-1). Finally, a duodenal obstruction may be seen in patients with SMA syndrome. In this setting, typically arising in a setting of rapid and significant weight loss, the third portion of the duodenum may be compressed by the acute angle between the SMA at its takeoff from the aorta and the aorta itself. Diagnosis is often made with computed tomography (CT) or magnetic resonance arteriography, which, in the appropriate clinical setting, documents the point of obstruction at this specific location and demonstrates a hyperacute angle of

SMA takeoff and reduced aortomesenteric distance.



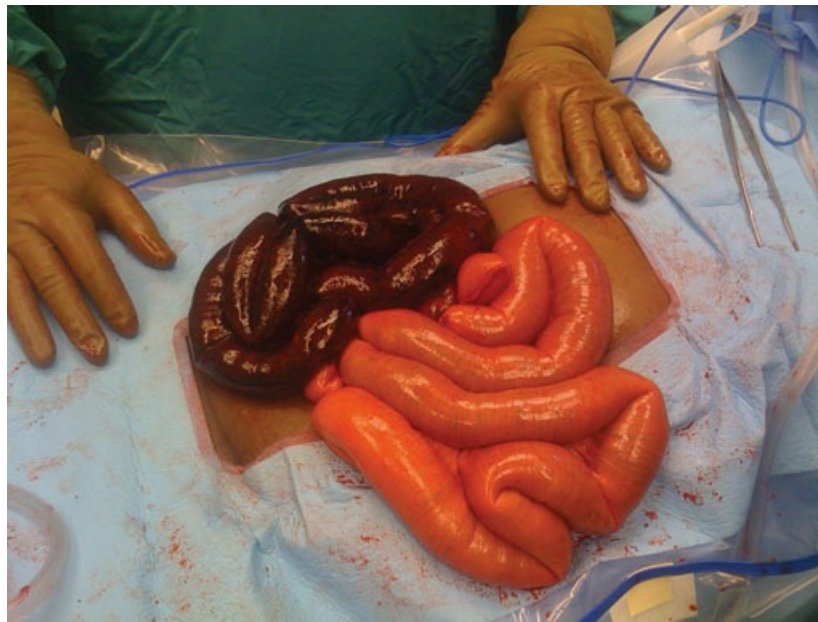

Figure 14-1 Operative photograph of the strangulated portion of the small intestine and the adjacent normal small intestine. The strangulation was caused by an adhesive band, leading to a volvulus of the strangulated segment.

Intrinsic Causes

Diseases intrinsic to the small bowel often cause thickening of the bowel wall. If this process continues, the lumen slowly becomes compromised, forming a stricture within the small intestine. Although liquid may pass, any solid or undigested particles may not be able to pass through the narrowed lumen, causing crampy abdominal pain. Strictures can be classified as benign or malignant. The most common cause for a benign stricture is from Crohn's disease (see section on Crohn's Disease of the Small Intestine). Other less common causes of a benign stricture include radiation enteritis, ulcers associated with chronic nonsteroidal anti-inflammatory drug (NSAID) use, and anastomotic strictures following a previous small bowel resection. Malignant strictures can be caused by any primary small bowel malignancy, such as adenocarcinoma, gastrointestinal stromal tumors (GISTs) or lymphoma, or by a tumor metastatic to the small intestine, such as malignant melanoma. Bowel obstructions from strictures are often incomplete and more commonly have an insidious onset. Many patients will note weeks of crampy abdominal pain with associated weight loss. Because the mesentery is not compromised, strangulation is not likely. Most malignant strictures will eventually require surgery, but many benign strictures may resolve with nonsurgical options.

Intraluminal Causes

Less commonly, a SBO results from the intraluminal impaction of a foreign body. In general, most foreign bodies that can negotiate the pylorus will pass through the small bowel. However, in some patients, the ileocecal valve (ICV) produces a slight narrowing that may form a barrier for some larger foreign bodies. In these situations, the foreign body becomes impacted at the valve and a bowel obstruction develops. Phytobezoars are concretions of poorly digested fruit and vegetable fiber that can be the cause of an

intraluminal obstruction. A gallstone ileus, in which a large gallstone erodes through the gallbladder into an adjacent loop of adherent intestine in the setting of cholecystitis, can also be an etiology for SBO, particularly in the elderly population. The stone migrates to the distal small bowel and causes intermittent obstructions of the intestinal lumen until it ultimately lodges at or near the ICV.

Intussusception, in which a portion of the intestine telescopes on itself leading to obstruction, can occur spontaneously in small children, but in adults, it is commonly caused by peristalsis acting on a “lead point” such as an intraluminal polyp or tumor. In the era of the high-speed 64-slice CT scan, incidental discovery of asymptomatic small bowel intussusception has increased. Although the problem is self-limited, persistence on recurrent CT scan or suspicious symptoms warrants further workup.

Pathophysiology

Fluid deficits typically evolve primarily as a function of emesis, decreased absorption, and hormonally stimulated secretion triggered by luminal distension. To a lesser degree, “third space” losses due to bowel wall edema and transudation of fluid into the peritoneal cavity may also occur. The combination of all of these fluid losses can lead to patients presenting with severe hypovolemia.

Electrolyte abnormalities vary with the location of the obstruction and duration of illness. The absorption of sodium, potassium, chloride, and hydrogen ions are all significantly decreased. In addition to this, hormonal influences cause intestinal secretion of these electrolytes. In extremely proximal SBO, the succus is highly acidic and vomiting results in a metabolic alkalosis. In distal SBO, success is more alkalotic, and metabolic acidosis is the result of persistent vomiting. The severity of electrolyte derangements increases with the duration of illness. Additionally, potassium losses compound as the renal system secretes potassium along with bicarbonate as a compensatory mechanism.

The most serious complication of SBO is strangulation of the involved intestine. In this setting, more common with closed loop and high-grade or complete obstructions, the bowel becomes ischemic and eventually infarcts as edema, kinking of the mesentery, and elevated intraluminal pressures impact mesenteric vascular patency. Local or systemic sepsis, and frank perforation of the affected bowel, may supervene. A number of clinical and laboratory parameters have been used in an attempt to predict progression of obstruction to the point of strangulation. Fever, tachycardia, leukocytosis, and localized abdominal tenderness have most commonly been cited as indicators of a higher risk of strangulation. In some series, the risk of strangulation has increased from 7% when one of these signs is present to 67% when all four are noted. However, it is critical to recognize that bowel infarction may evolve even in the absence of these signs, and all four can be present without infarction having occurred. However, if any one of the four is present, prompt surgical intervention is advised because the risk of strangulation does increase. The risk of infarction also appears to rise in patients with high-grade obstruction who are managed nonoperatively for more than 24 to 48 hours, assuming there are no signs of resolution in that time frame.

Clinical Presentation and Evaluation

History

Common presenting symptoms of SBO are detailed in Table 14-1. A detailed past medical history, including notation of prior abdominal surgeries or illnesses, is of utmost importance. Patients should also be asked about

prodromal bulges or focal pain that may herald the presence of a hernia. Individuals with vague and chronic symptomatology prior to the onset of frank obstructive symptoms may have underlying disease states, such as inflammatory disease or neoplasia. The typical onset of acute SBO is marked by colicky abdominal pain in the periumbilical region, given the midgut autonomic innervation pathways of the majority of the small intestine. Pain may become steadier as peristaltic activity lessens and generalized bowel distension progresses with the diathesis. As mentioned earlier, pain and tenderness that begin to localize in a more somatic pattern should heighten concern for bowel ischemia and peritonitis with attendant parietal peritoneal irritation. Nausea and vomiting are prominent complaints in many patients, although the onset of these symptoms may be delayed in more distal obstructions because of small bowel capacitance. As bacteria begin to break down the intraluminal contents, the vomitus may take on a “feculent” characteristic. Abdominal distension is also more prominent with distal obstruction for the same reason and may be unimpressive with very proximal obstructions. Constipation, and in particular the lack of any flatus (obstipation), is a particularly ominous sign for higher-grade obstruction, but may not be immediate, given the potential for passage of air and stool already in the colon at the onset of illness. Conversely, in partial SBO, passage of stool, even loose stools, and some flatus may persist despite the obstructive process.

TABLE 14-1 Symptoms and Signs of Bowel Obstruction

Symptom or Sign	Proximal Small Bowel (Open Loop)	Distal Small Bowel (Open Loop)	Small Bowel (Closed Loop)	Colon and Rectum
Pain	Intermittent, intense, colicky, often relieved by vomiting	Intermittent to constant	Progressive, intermittent to constant, rapidly worsens	Continuous
Vomiting	Large volumes, bilious and frequent	Low volume and frequency; progressively feculent with time	May be prominent (reflex)	Intermittent, not prominent, feculent when present
Tenderness	Epigastric or periumbilical; quite mild unless strangulation is present	Diffuse and progressive	Diffuse, progressive	Diffuse
Distention	Absent	Moderate to marked	Often absent	Marked
Obstipation	May not be present	Present	May not be present	Present

Reprinted with permission from Saund M, Soybel DL. Ileus and bowel obstruction. In: Mulholland MW, Lillemoe KD, Doherty GM, et al, eds. Greenfield's Surgery: Scientific Principles & Practice. 4th ed. Philadelphia, PA: Lippincott Williams & Wilkins; 2006:770. Adapted from Schuffler MD, Sinanan MN. Intestinal obstruction and pseudo-obstruction. In: Sleisenger MH, Fordtran JS, eds. Gastrointestinal Disease. 5th ed. Philadelphia, PA: WB Saunders; 1993:898.

Examination

Patients with SBO typically present after a period of pain, often associated with nausea and vomiting, and attendant fluid and electrolyte disturbance. Patients may appear acutely distressed in the early, colicky phases of the illness or may appear lethargic because dehydration and electrolyte disturbances ensue. Tachycardia, dry mucous membranes, decreased skin turgor, and even relative hypotension may be seen in more advanced cases. The abdomen is frequently distended, again depending on the location of the obstruction. Surgical scars and areas of potential herniation should be carefully examined. In obese patients, areas of focal contour change,

erythema, or tenderness near a surgical scar may be the only clue to bowel incarceration within an otherwise occult hernia. On auscultation, high-pitched sounds and rushes may be noted early in the illness, and a dearth of bowel activity is characteristic as distension progresses or peritonitis ensues. The abdomen may be tympanitic if the intestine is distended with air or dull to percussion if the bowel loops are fluid filled or ascites has evolved. Diffuse mild tenderness is frequent and often will improve after acute decompression via a nasogastric tube, assuming bowel ischemia has not already occurred. Patients with impressive persistent tenderness or more advanced peritoneal signs, such as percussion tenderness, rebound tenderness, and fear of movement, may have already progressed to advanced disease, and such findings should prompt more urgent surgical intervention.

Radiographic Studies

An abdominal series including supine and upright abdominal films and an upright chest radiograph are the most valuable initial studies. These studies may document other processes that can mimic the presentation of SBO. Specific inspection should be made for renal or biliary calculi, pneumoperitoneum (“free air”), pneumatosis intestinalis, pneumobilia, portal venous gas, and pneumonia. In the absence of confounding illness, typical findings would include bowel distension proximal to the point of obstruction and collapse of the bowel, manifested by nonvisualization on the radiograph, distal to the same point (Figure 14-2). Air-fluid levels may be seen on upright films and denote a lack of normal propulsive activity in affected loops of intestine. Focal loops of intestine that are persistently abnormal on serial films may represent closed loop obstruction. It is important to recognize that fluid-filled loops of obstructed bowel may blend with other soft tissue densities on radiography and mislead the clinician who does not see a “typical” obstructive pattern. On the other hand, if the bowel is massively distended with air, it may be difficult to distinguish the small and large bowel. In such settings, water-soluble contrast enema may help exclude the possibility of a large bowel obstructive mechanism.



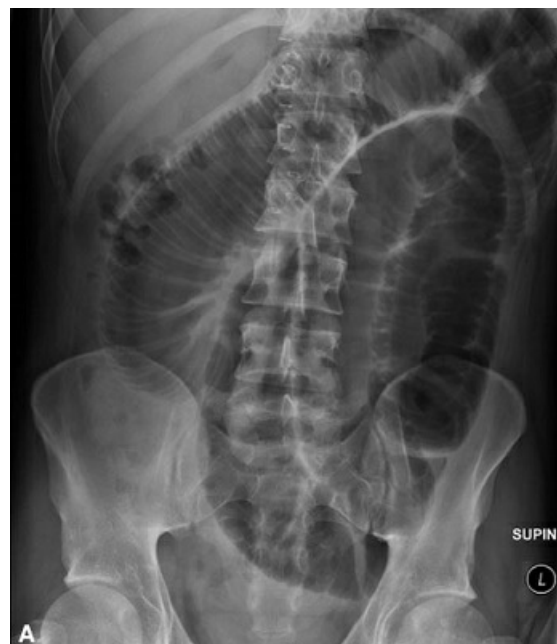

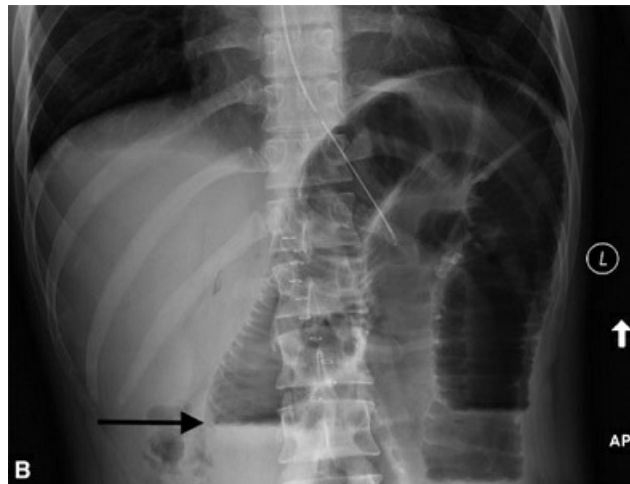

Figure 14-2 Mechanical small intestinal obstruction. A, Decubitus abdominal radiograph. There are many centrally located loops of air-filled small intestine and no gas at the periphery of the abdomen. Valvulae conniventes are shown. B, Upright abdominal radiograph. An air-fluid level is seen (*arrow*).

CT may be very useful in settings of diagnostic confusion, given its ability to delineate confounding illnesses such as nephrolithiasis, diverticulitis, and pancreatitis, or mesenteric vascular disease. Swirling of the small bowel mesentery on CT, the “whirlpool sign,” is highly suggestive of volvulus, closed loop obstruction, and internal hernia. It also has the capacity to demonstrate dilated, fluid-filled small intestinal loops, which as noted earlier, can be missed on plain films and may even demonstrate a transition zone between dilated and decompressed small intestine, documenting SBO as the source of illness (Figure 14-3). It can accomplish many of these goals even without the administration of oral contrast and is assuming a more prominent role in evaluating the patient with suspected SBO. However, as evidenced by the incidental intussusception, CT findings may not correlate with clinical findings, and it is not uncommon for CT to mimic closed loop obstruction or internal hernia.



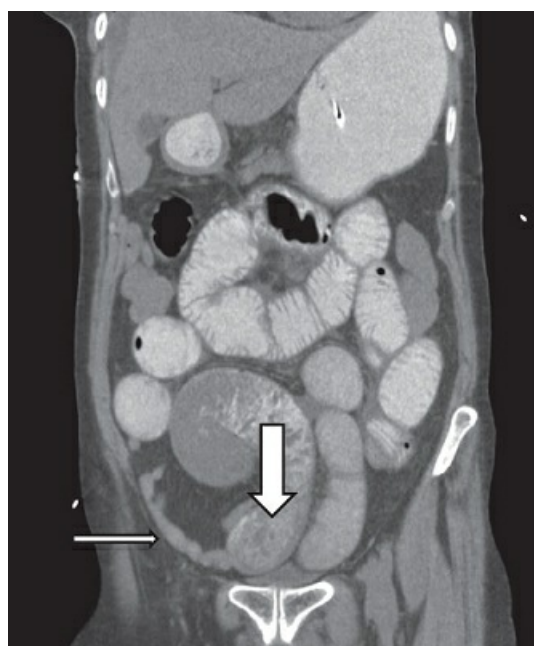

Figure 14-3 Computed topography scan demonstrating mechanical small bowel obstruction. The *thick, vertical arrow* points to dilated bowel proximal to the point of obstruction. The *thin, horizontal arrow* points to the decompressed distal small bowel, with a clear transition point between these two segments evident on the scan.

Contrast studies of the small intestine are useful in the patient with persistent partial obstructive symptoms, or when it is difficult to distinguish paralytic ileus from mechanical obstruction. It is important before pursuing such studies to exclude colonic obstruction or mesenteric occlusive disease, because the contrast enema and angiogram used to evaluate for these entities may be obscured by the contrast used for the small bowel follow-through study. Small bowel contrast studies are usually not necessary in the acute, high-grade setting, in which clinical findings, plain film results, and CT are typically adequate to guide management.

Laboratory Data

Laboratory data are not specific in SBO but may be of value in excluding other pathologies and guiding resuscitation. Leukocytosis, particularly if it persists despite nasogastric decompression and fluid resuscitation, may be a sign of progression toward ischemia. Electrolytes should be closely monitored. A hypokalemic, “contraction” alkalosis is common in patients with advanced dehydration. Hyperamylasemia may be seen with SBO, but if it is marked in degree, it may heighten the suspicion for acute pancreatitis as a confounding illness. Urinalysis is important in excluding evidence for urinary infection or stone disease as a source of symptoms. Lactic acidosis, particularly in the setting of adequate volume administration, may signal bowel ischemia, although frank infarction may be seen without acidosis, and its absence should not be overinterpreted in the patient who is failing to resolve with appropriate nonoperative measures.

Differential Diagnosis

Paralytic, or adynamic, ileus is the most frequent differential diagnostic entity considered in the setting of possible SBO. In this process, bowel motility is suppressed as a consequence of systemic or inflammatory illness, and the bowel may become distended and the patient obstipated in a pattern not unlike that of SBO, despite the lack of a mechanical obstruction. Narcotics, bed rest, trauma, hypothyroidism, electrolyte deficiencies (especially potassium, calcium, magnesium, and phosphate), anesthesia, psychotropic medication, and systemic or peritoneal inflammatory illnesses or sepsis are all common causes of ileus. Pain, nausea, and emesis, and abdominal distension may all be seen similar to the pattern of SBO, although subtle differences may be noted in the pattern of these symptoms. Typically, plain films will demonstrate diffuse bowel dilation, including both the small and large intestine, without evidence of a transition zone (Figure 14-4). Contrast enema to exclude colonic obstruction, and, if this condition is excluded, small bowel contrast study may be required in cases where the distinction between ileus and mechanical obstruction remains difficult.



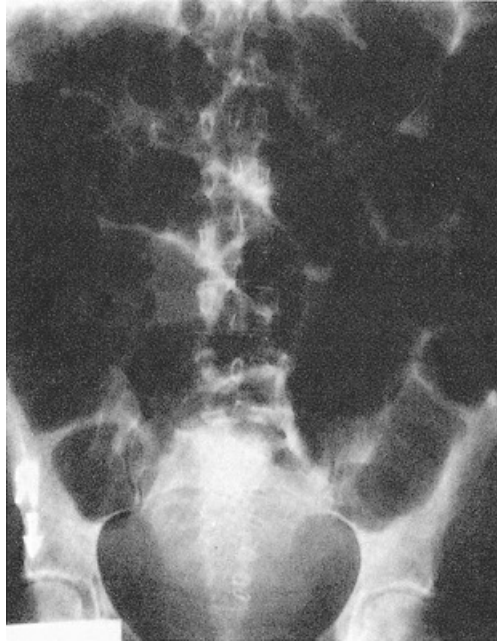

Figure 14-4 Abdominal radiograph showing paralytic ileus of the small bowel. This condition is differentiated from mechanical small bowel obstruction and colonic obstruction by air in the distal sigmoid colon and rectum as well as the small intestine.

The development of a postoperative ileus (POI) is common following major abdominal surgery. The cause of POI is multifactorial but is related to the stress of surgery, fluid and electrolyte imbalances, and pain management, especially with narcotics. After major gastrointestinal (GI) surgery, bowel function is slow to return and is the major reason for the longer hospitalizations observed following colonic surgery compared with many other abdominal operations. To try to minimize POI, many institutions use a “fast-track” protocol to help limit the duration of the POI. These programs usually include the avoidance of nasogastric tubes, early ambulation, avoidance of fluid overload, and early introduction of a diet following major GI surgery. The use of “fast-track” protocols, as well as selective opioid antagonists such as alvimopan, has decreased the duration of POI.

Treatment

The treatment of SBO begins with resuscitation. The correction of fluid and electrolyte deficits should commence even as initial diagnostic studies are being accomplished. Typically, this will include intravenous volume replacement with isotonic solutions, tailored and supplemented as dictated by any specific electrolyte abnormalities encountered. It is important to establish euvolemia before aggressively replacing electrolytes such as potassium, because rapid rises in the serum level may be encountered if renal perfusion has not been restored. Frequent assessment of urine output via a Foley catheter is the best simple tool for assessing adequacy of volume replacement and may be supplemented in the setting of complicated cardiac disease by invasive central pressure monitoring, if necessary. In adults, an hourly urine output of at least 0.5 mL/kg is usually indicative of adequate volume resuscitation.

Nasogastric decompression is typically commenced via nasogastric tube placement to control emesis and allows for the monitoring of ongoing fluid and electrolyte losses. This will also decrease the amount of

effluents that can be aspirated but increases the risk of microaspiration secondary to the suppression of the gag reflex and stenting open the gastroesophageal junction. The patient is given nothing per mouth and followed closely for response to initial resuscitation. Recently, however, randomized, controlled trials have found decreased time to resolution and operative rates with the administration of PO water-soluble contrast medium, which challenges the historical dogma of strict nothing by mouth status and gastric decompression as the cornerstone of SBO treatment.

If the obstruction is partial or low grade and there is a history of prior abdominal surgery with no palpable hernia, the obstruction is likely adhesive in nature, with an approximately 80% chance of resolution if the above-mentioned measures are followed. Patients who have an incarcerated hernia should have reduction of the same, if possible, and close observation thereafter to ensure that the obstructive process resolves. It is important to be aware that occasionally a “reduction en mass” can occur, in which the hernia sac is reduced with the contents as a unit, and therefore the contents may remain compromised despite being internalized. An unsuccessful reduction may manifest as persistent pain or tenderness, with or without inflammatory examination or laboratory findings. Repair of the hernia following the resolution of any obstructive signs should then be accomplished to prevent recurrence. Nonreducible hernias should be urgently repaired following rapid volume resuscitation and correction of any severe electrolyte disturbances. Individuals who have no prior surgery or externally demonstrable hernia on which to blame the obstruction should be prepared for surgery, provided the diagnosis seems clear, because a high percentage of such patients will have conditions such as neoplastic lesions or internal hernia that will require operative management. Similarly, patients with complete or high-grade obstructions should generally be prepared for prompt surgical intervention, because in this setting the likelihood of resolution is diminished and the risk of bowel ischemia is heightened. Patients in whom nonoperative therapy is initially justified should be taken to surgery if there is an evidence of deterioration as manifested by exam changes, fluid requirements, radiologic signs, or laboratory parameters or if there is no definite clinical and radiologic improvement. Depending on patient and diagnostic factors, many surgeons will attempt nonoperative management for 1 to 5 days. Early postoperative obstruction requires an extra measure of patience as the majority will resolve within 2 weeks as acute, bulky adhesions and associated postoperative bowel edema begin to mature and resolve, respectively; furthermore, reoperation after the first week can be exceptionally dangerous because of the acute adhesions leading to a higher risk of serosal tears and enterotomies. Patients with known carcinomatosis, with recurrent obstructions in the setting of multiple prior operations and a known hostile abdomen, or with known radiation enteritis may also be candidates for a longer period of nonoperative management.

If surgery is required, preoperative antibiotics are given to cover gram-negative aerobes and anaerobes, which may proliferate in the normally sterile, but now obstructed and stagnant, small bowel. At laparotomy, adhesions are divided, hernias reduced and repaired, and the bowel carefully inspected to ensure integrity of its blood supply. If there is question in regard to bowel viability, intraoperative assessment with fluorescein dye or Doppler ultrasound to assess perfusion may augment clinical evaluations of bowel viability such as color, bleeding, and peristalsis. No test is foolproof, and if the surgeon has significant concern, a second-look operation in 24 hours may be appropriate. Care to not be overly aggressive in resection is especially important in patients with underlying Crohn’s disease, or when the amount of remaining small intestine is approaching the range of 100 cm, after which there would be a high likelihood of dependence on long-term parenteral

nutrition. Clearly compromised bowel should be resected. If neoplasia is found, an appropriate resection is accomplished. In general, it is possible to reanastomose the small bowel primarily, although delay of this until a second-look operation in the acute and questionably viable setting, or following temporary stoma diversion in complicated situations, is occasionally necessary. If intussusception is found to be the cause of SBO in the adult, resection is recommended because of the high likelihood of a lead point lesion, as opposed to in children, where spontaneous intussusception (most commonly ileocolonic) is often able to be managed nonoperatively with pneumatic or contrast enema reduction.

A number of series have now been published evaluating the use of laparoscopy in SBO. Although success with this approach in a modest number of cases is well documented, hazards with laparoscopic access and bowel manipulation in the face of distension limit the widespread application of this technique, particularly in the multiply reoperated and surgically hostile abdomen. Interest in this area, and successful use particularly with uncomplicated adhesive obstructions and more proximal obstructions, will likely continue to evolve in the future.

Complications

Wound infection, anastomotic leak, abscess, peritonitis, and fistula formation may all complicate operative intervention for SBO, especially when bowel infarction and/or resection have occurred. Overall, mortality is <1% for laparotomy in the setting of uncomplicated SBO but may exceed 25% when strangulation or perforation has occurred. With extensive resection, short bowel syndrome can eventuate and necessitate long-term parenteral access and nutritional support. Recurrent obstruction may also be seen, as in any postlaparotomy patient. Interest in the prevention of recurrent obstruction with chemical or barrier devices intended to limit adhesion formation continues, although to date there is insufficient evidence of efficacy to justify routine use. Currently, a commercially available barrier composed of sodium hyaluronate and carboxymethylcellulose has been shown to be effective in reducing adhesions after laparotomy. However, it has not been proven to diminish the incidence of recurrent bowel obstruction in prospective studies.

Crohn's Disease of the Small Intestine

Significance and Incidence

Crohn's disease, first described in 1932, has a worldwide prevalence of 10 to 70 cases per 100,000 population, with the North American prevalence ranging as high as 200 cases per 100,000. A detailed understanding of its underlying cause remains elusive. It occurs primarily in industrialized nations and appears to be related to underlying genetic as well as environmental factors. First-degree relatives of affected patients have a 30-fold higher risk of developing the disease than does the general population, and disease concordance is significantly higher in monozygotic than in dizygotic twins, suggesting a genetic correlation. Thus far, more than 200 genes have been associated with Crohn's disease. One of the first genes identified was *IBD1*, encoding the protein NOD2, which takes part in immune signaling in reaction to bacterial peptides; this gene is mutated in 40% of young patients with Crohn's disease. Many of the other genes involved are also related to immune function. Environmental factors that have been implicated include NSAID use and smoking. Current understanding would suggest that, under the influence of predisposing genetic and environmental factors, sustained mucosal immune responses to luminal microflora are responsible for the disease.

The timing of onset of disease has a bimodal distribution, with an early peak in the late teens and early twenties, and a later one in the sixth and seventh decades. The distribution of the disease can be anywhere from the mouth to the anus, although small intestinal and colonic involvement are most common. The ileocecal area is involved in 40% to 50% of patients, localized to the small intestine only in 30% to 40%, and isolated to the colon in 20%. The disease may go into prolonged remission but tends to have a recurring course with intermittent flares or exacerbations, and is not curable. As such, it is a significant public health problem.

Pathophysiology

Crohn's disease is a chronic, transmural inflammatory condition of the alimentary tract and may include extraintestinal manifestations affecting the skin, eyes, mouth, joints, and biliary system (see also the section on Clinical Presentation). Patients with inflammatory bowel disease, including those with Crohn's disease, appear to have an increased number of surface adherent and intracellular bacteria in the bowel epithelium, and, as stated earlier, likely have genetically determined abnormal host immune responses that allow for continued immune activation and changes in the epithelial mucosal barrier. The end result of this sustained immune and inflammatory response, mediated by a wide range of cytokines, arachidonic acid metabolites (including prostaglandins), and reactive oxygen metabolites (including nitric oxide), is tissue destruction and clinically manifest disease. As outlined earlier, it appears likely, on the basis of current understanding, that a combination of genetic, environmental, and microflora-induced events leads to the evolution of disease in a complex, synergistic fashion. No specific genetic alteration, infectious agent, or environmental stimulus single-handedly explains this process.

Crohn's disease can be distinguished from chronic ulcerative colitis (CUC) by a number of its clinical features, although 10% to 15% of cases remain "indeterminate" after careful investigation. This may include patients treated for years for CUC, including those with total proctocolectomy and pouch reconstruction who later develop manifestations of Crohn's disease. Common distinguishing features are detailed in Table 15-6 of Chapter 15. Recognized distinctions include the tendency of Crohn's disease to involve segments of the GI tract other than the colon, with areas of sparing ("skip lesions") between affected areas. Transmural involvement and the associated tendency to develop fistulae, as well as the presence of noncaseating granulomata on histology, are also characteristic of Crohn's disease. Ulcerative colitis, on the contrary, is a mucosal disease, always involves the rectum, and may spread in confluent fashion proximally in the colon, but without skip lesions. It does not affect the small intestine (except as so-called backwash ileitis). Because of its transmural nature and tendency to have periods of remission and exacerbation, Crohn's disease may also lead to the development of fibrotic strictures and obstructive symptomatology.

On gross inspection, the bowel involved with Crohn's disease may demonstrate fat wrapping or creeping of the mesenteric fat up onto the bowel serosa, and the bowel itself may appear thickened (Figure 14-5) and erythematous. The mesentery is often thickened and shortened and harbors lymphadenopathic nodes. The adherence of inflamed loops of bowel to the abdominal wall, bladder, other loops of intestine, spleen or liver, with or without frank fistula formation, may be seen. If fistulization occurs, abscesses may also be noted, including retroperitoneal and intra-abdominal abscesses. With repeated episodes of inflammation, the bowel wall may become increasingly fibrotic, resulting in the formation of fibrostenotic strictures. Perianal fistulae

are a particularly vexing manifestation of Crohn's disease and are more common in patients with colorectal involvement than in patients with isolated small bowel disease.



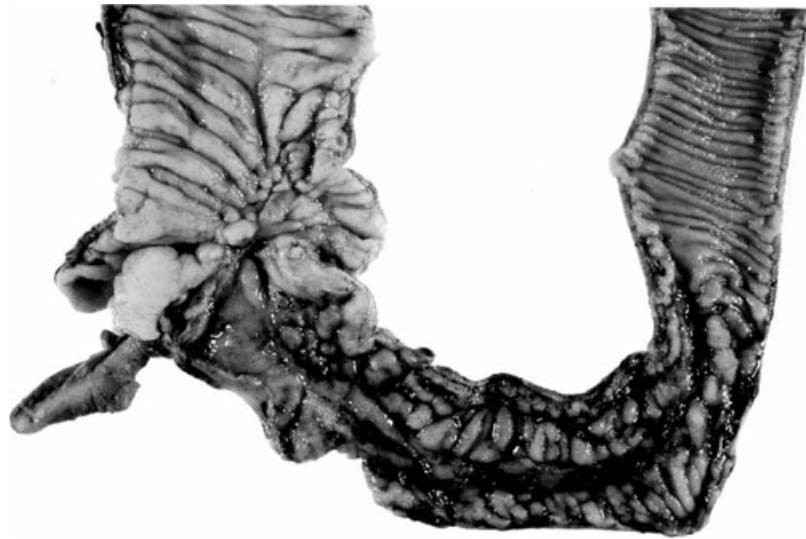

Figure 14-5 Right colon and terminal ileal specimen from a patient with Crohn's disease demonstrating a narrowing of the diseased segment related to chronic transmural inflammation.

The bowel mucosa may exhibit aphthoid ulceration, fissures, and crypt abscesses on endoscopic and histologic review. Noncaseating granulomata are characteristic and are seen in 60% of cases histologically, although they may be missed on endoscopic biopsy, which typically samples only the mucosa.

Clinical Presentation

The common presenting triad of Crohn's disease includes abdominal pain, diarrhea, and weight loss. The symptoms are typically gradual in onset and progressive over time, although a waxing and waning of symptom severity is common. The pain can be related to partial obstruction caused by edema and, in more established cases, fibrotic strictures. In such settings, patients may have associated nausea and vomiting, and may notice increased symptoms when higher residue foods are consumed. Right lower quadrant pain is frequent, based on the frequency of ileocecal involvement, although other areas may well be affected depending on disease distribution. Bleeding is uncommon with Crohn's disease, in contradistinction to ulcerative colitis, in which bloody diarrhea is a relatively frequent presentation. As the disease progresses, constitutional symptoms including malaise, fatigue, fever, weight loss, and anorexia are common.

Perianal involvement, particularly irregular and multiple anal fistulae, should heighten the concern of Crohn's disease. Fissures and abscesses may also occur. Perianal manifestations are most common in patients with colonic involvement, although they can be seen in patients who otherwise appear to have isolated small bowel disease. Occasionally, intervention on what appears to be a simple perianal abscess or fistula will lead to poor wound healing or incomplete response to treatment, which may be a harbinger of Crohn's disease.

Extraintestinal manifestations of Crohn's disease are more common when colonic disease is present, and may include ocular (conjunctivitis, iritis, uveitis, iridocyclitis, episcleritis), skin (pyoderma gangrenosum, erythema nodosum), joint (ankylosing spondylitis, hypertrophic osteoarthropathy, arthritis), and biliary (sclerosing cholangitis, pericholangitis, granulomatous hepatitis) manifestations, as well as vasculitis and

aphthous stomatitis. Often, these manifestations will respond to control of the underlying bowel disease.

Nutritional losses frequently accompany Crohn's disease because of diminished oral intake and impaired absorption, particularly with terminal ileal disease. Hypoalbuminemia, deficiencies of fat-soluble vitamins (A, D, E, and K), and deficiencies of vitamin B₁₂ may be seen. Gallstones are frequent in long-standing disease because of lithogenic bile brought on by a loss of terminal ileal bile salt reabsorption. Growth retardation and developmental delays are accordingly common in younger patients. Nutritional support, given parenterally or enterally depending on the patient's presentation, can correct these deficits and is a critical part of early treatment in the patient with more advanced disease.

Although some patients present with urgent issues such as acute bowel obstruction or abscess, the majority of patients present with a more indolent course. There are no laboratory studies specific for the diagnosis, and a careful evaluation of the history and presenting findings is important in triggering diagnostic suspicion. In the nonemergent setting, endoscopic and contrast evaluations of the GI tract will often help establish the likely diagnosis. Colonoscopy with visualization of the terminal ileum, or barium enema with inspection of the terminal ileum as well, and small bowel contrast studies (Figure 14-6) are the most useful diagnostic evaluations. Findings may include ulceration, edema, stricture, or fistula formation. In patients with the signs or symptoms of abscess or mass effect, or when other diagnostic possibilities are also under consideration, CT may be very helpful and may demonstrate phlegmon, abscess, bowel thickening, partial obstruction, and, occasionally, fistulae. An enteroclysis study of the small intestine may be helpful when standard small bowel follow-through is inconclusive. This test involves intubation of the small intestine with an injection of air and contrast to allow mucosal detail to be outlined more precisely than can be achieved with standard small bowel contrast examination or CT enterography. Endoscopic biopsies may be helpful, but because they sample primarily mucosa, they often fail histologically to prove the diagnosis of Crohn's disease. Esophagogastroduodenoscopic examination and/or upper GI contrast examination may also be important in the patient suspected of having foregut involvement. Capsule endoscopy, discussed more fully later in this chapter, has been employed increasingly for the diagnosis of Crohn's disease as well as other small intestine pathology in settings in which standard endoscopic and radiologic assessments are inconclusive. It is important to rule out a stricture before doing such a study, because the capsule may be retained at the stricture if this is not recognized. Cystography or cystoscopy, and detailed vaginal examination, may also be helpful in the patient with suspected urinary or vaginal fistulae.



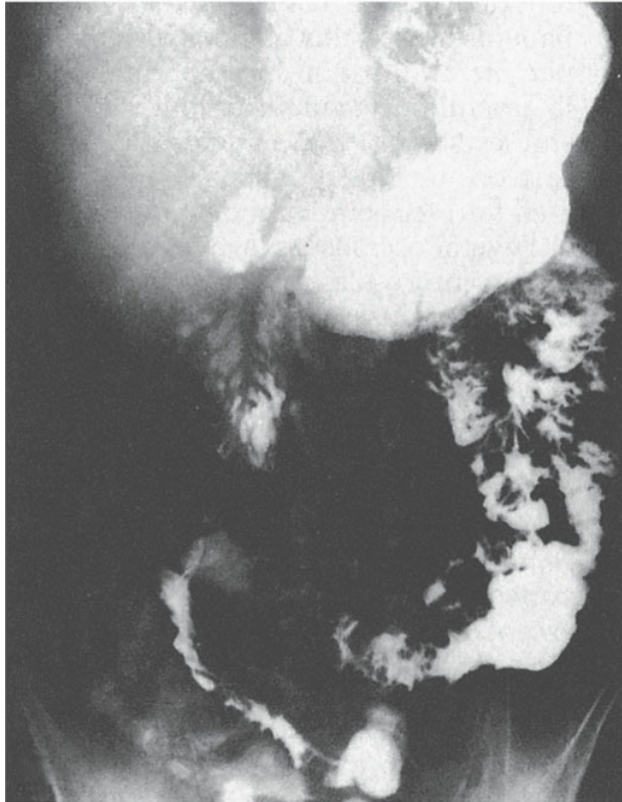

A



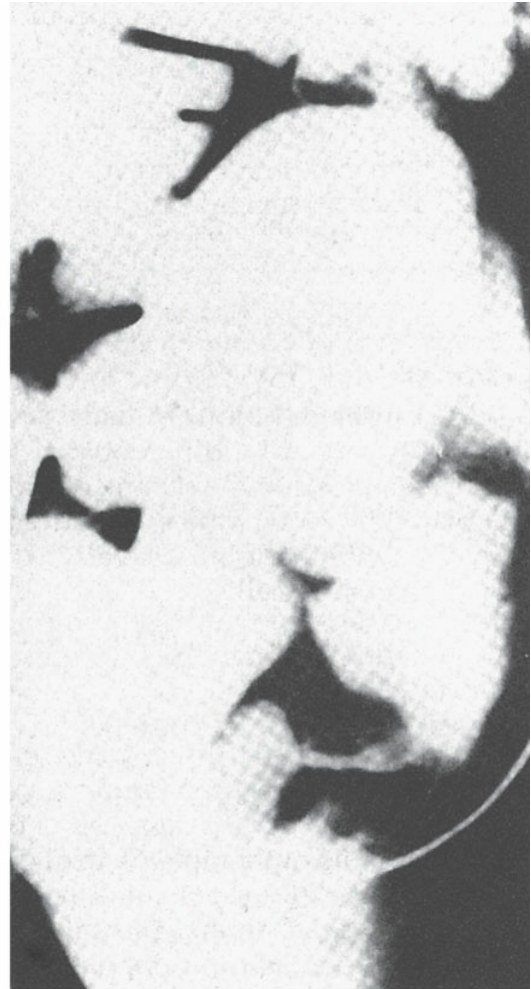

B

Figure 14-6 **A**, Small bowel study showing a narrowed segment of distal small bowel and a similar change in the antrum of the stomach. The mucosal pattern of the bowel is altered by pseudopolyps, and the valvulae conniventes are absent. The upper small bowel suggests skip areas of Crohn's disease involvement, whereas the distal bowel is narrowed and contiguously involved with Crohn's disease. **B**, Small bowel study showing the "string sign of Kantor" in the terminal ileum adjacent to the cecum, with proximal dilation of the ileum.

Differential Diagnosis

Crohn's disease and ulcerative colitis may be hard to distinguish, particularly when the involvement is primarily colonic and diffuse. Other colitides may also be hard to differentiate in the acute setting, although they generally lack the prodromal illness common in patients with Crohn's disease. Acute appendicitis, acute regional ileitis caused by *Yersinia* infection, pelvic inflammatory disease, and tuberculosis of the bowel may also be confounding diagnostic possibilities.

Treatment

Medical Therapy

Medical management of Crohn's disease can include a variety of measures that control symptoms, compensate for side effects of the disease, and impact the underlying inflammatory process. Symptom management can

include analgesic therapy and suppression of bowel motility, as well as wound care measures for patients with fistulae. Compensatory therapy typically includes fluid, and often nutritional, management, preferably using enteral approaches, although parenteral administration and complete bowel rest are not uncommonly required for severe disease. Control of the inflammatory diathesis can often be achieved with an expanding array of pharmacologic agents.

Antidiarrheal agents including loperamide, diphenoxylate, codeine, and cholestyramine may help in symptom management. They should be used with care and have their greatest utility in patients with chronic diarrhea related to short bowel from prior resections or chronic diarrhea not associated with obstructive features. They can lead to paralytic ileus, bacterial overgrowth, and even toxic megacolon if used injudiciously. Cholestyramine has its greatest efficacy in patients with bile salt-induced diarrhea caused by ileal disease and/or resection. Simple lactose avoidance and/or the use of lactase supplementation may also help with diarrheal symptomatology.

Nutritional support is often required in patients with chronic and subacute presentations. Enteral nutrition, with its capacity to preserve mucosal and hepatic cellular structural integrity and function, its lower cost, and its superior safety profile, is preferable. Elemental diets have not been demonstrated to be superior to standard enteral formulas, and although they have the theoretical appeal of minimizing the work of digestion, they are generally not palatable and typically require tube administration. Patients with obstructive features, severe disease, and fistulas (especially proximal small bowel fistulas) will often require parenteral administration. Replacement of vitamins, including those absorbed in the terminal ileum as outlined earlier, is frequently necessary. In severely malnourished patients, refeeding syndrome should be anticipated as feedings are commenced. Particular attention should be given to the serum electrolytes, especially phosphate, because chronic depletion becomes taxed by the sudden need to process and store intracellular energy substrates.

Pharmacologic agents used in the management of Crohn's disease exert effect via inflammatory and immune modulation and are an area of ongoing study. Sulfasalazine was one of the first agents recognized to have efficacy, particularly for colonic disease, when it was noted that patients taking this drug for arthritic complaints would often note improvement if they had concomitant colitis. In the distal ileum and colon, intestinal bacteria remove the sulfonamide moiety of sulfasalazine, and the 5-aminosalicylate component is thereby released where it may exert anti-inflammatory effects. It appears that this effect may be caused by the inhibition of nuclear factor κ B, which is a potent inflammatory cytokine. It may also limit the production of prostaglandins and leukotrienes and assist as a scavenger of reactive oxygen metabolites. Newer preparations of 5-aminosalicylic acid (mesalamine) allow delivery of this agent without the sulfonamide moiety to the more proximal small bowel on the basis of pH-dependent or slow-release matrices.

Corticosteroids have significant efficacy in Crohn's disease, particularly when it is unresponsive to 5-aminosalicylate compounds. Topical agents via suppositories and enemas are useful for disease limited to the distal colon but do not impact small bowel disease. Prednisone in doses up to 60 mg/day can be used orally for more severe disease. A clinical response is seen in the majority of patients within 7 to 10 days of treatment. Intravenous steroids such as hydrocortisone or methylprednisolone can be used for patients unable to tolerate enteral dosing. Budesonide, which is 90% eliminated on first-pass metabolism in the liver, offers the hope of luminal steroid benefit while minimizing systemic toxicities. Adverse effects correlate with the dose and duration of therapy and include hypertension, cataracts, osteoporosis, weight gain, striae, and adrenal

suppression. Budesonide has its greatest effect on terminal ileal and right-sided colonic disease and is slightly less efficacious, overall, than conventional corticosteroids.

Immunosuppressive and immune-modulating agents including azathioprine, 6-mercaptopurine, methotrexate, cyclosporine, tacrolimus, and mycophenolate mofetil may be useful, particularly in patients unresponsive to steroids, or as part of a strategy to minimize steroid requirements and toxicity in patients remaining dependent on the same. Azathioprine and 6-mercaptopurine, to which azathioprine is metabolized in red blood cells, take 3 to 6 months to achieve effect. They have been shown to be of value in preventing relapse of disease once remission has been medically or surgically induced, a benefit that steroids lack. GI side effects including liver function abnormalities and pancreatitis may be seen with these agents, as may bone marrow toxicity. Methotrexate may also have remission-sustaining benefits. Cyclosporine has been found to be of use in fistulous Crohn's disease unresponsive to other therapies including steroids and antibiotics (especially metronidazole). Particular concern for nephrotoxicity is required with cyclosporine therapy, and prophylaxis for *Pneumocystis carinii* pneumonitis is recommended in patients on continued treatment with this agent.

Biologic agents have been in use for the treatment of Crohn's disease for nearly 20 years and have been a powerful addition to the medical arsenal. Biologics are genetically engineered medications made from living organisms and their products. The first approved biologic for Crohn's disease was infliximab, a chimeric monoclonal antibody directed against tumor necrosis factor- α . Infliximab has been shown in prospective studies to have significant efficacy in patients with steroid-resistant moderate to severe Crohn's disease with active inflammation. This agent has also documented effectiveness in the management of enterocutaneous fistulae associated with Crohn's disease (including perianal fistulae) and is effective, although expensive, as maintenance therapy. Its major drawback is infusion reactions, thought to be due to the mouse component of the antibody. Because of these reactions, the intravenous infusions must be done in a monitored setting, resulting in very expensive infusion costs. More recently, adalimumab has been approved for the treatment of moderate to severe Crohn's disease. Adalimumab is also a monoclonal antibody directed against tumor necrosis factor- α . Because adalimumab is 100% human, there are less adverse reactions compared with infliximab. Furthermore, adalimumab is administered via a subcutaneous injection and therefore can be done at home. The latest biologic to be approved is certolizumab. As with adalimumab, there seem to be fewer reactions to certolizumab because there is no mouse component. Certolizumab is also a subcutaneous injection but has the added benefit of longer half-life and therefore less frequent administration. Interestingly, despite the fact that all these agents seem to work on a similar mechanism, patients may have different responses to different biologics. Therefore, if one seems to be losing its efficacy, it may be reasonable to try a different agent.

Surgical Therapy

Surgical therapy in patients with Crohn's disease is reserved for complicated disease and disease refractory to medical management (Table 14-2). Complications that may require surgical management can include enteric fistulas, obstruction, and perforation. Hemorrhage is a rare indication for surgical intervention in Crohn's disease. Many fistulas can be managed medically, but enterovesical fistulas usually require medical management to prevent recurring urosepsis and eventual renal dysfunction. Because of the likelihood of the

recurrence of Crohn's disease after surgery (as high as 40% within 5 years and 75% within 15 years of operation), the basic surgical strategy is one of disease management rather than radical extirpation. Thus, with small intestinal disease, limited bowel resection to grossly normal bowel is typically accomplished. There is no need to achieve microscopically normal margins, and indeed overly aggressive resection may predispose the patient long term to short bowel syndrome, given the propensity for recurrent disease. When recurrence is seen, it is most commonly proximal to the site of prior disease, although this is not always the case. In the setting of fibrotic, chronic strictures, stricturoplasty may be employed to relieve obstructive symptoms and minimize bowel resection.

TABLE 14-2 Indications for Surgery, Crohn's Disease

Perforation
Fibrotic stricture
Acute complete bowel obstruction
Chronic partial bowel obstruction
Fistula (e.g., enterocutaneous, enterovesical, enterovaginal)

Because patients with Crohn's disease often have bacterial colonization of the small intestine and at least partial obstructive pathology, mechanical bowel preparation (when possible) and antibiotic prophylaxis are advisable. Septic, anastomotic, and wound complications are not uncommon. Primary anastomosis is usually possible, although temporary stomas may be required in the setting of advanced peritonitis or the septicly complicated patient on immunosuppressive medical therapy. Removal of the appendix to prevent future diagnostic confusion has traditionally been recommended at the time of management of small intestinal Crohn's disease, provided the base of the appendix at the insertion to the cecum is not itself involved, in which case fecal fistula may complicate the appendectomy.

Patients with fistulas who fail to respond to medical management can be managed with resection of the communicating bowel and simple debridement or limited excision of the communicating cutaneous or nonenteric visceral tract. For patients with established abscesses, percutaneous drainage and optimization of medical management, with delayed surgical intervention if necessary, is appropriate. If perianal fistulas fail to respond to medical management, options can include simple drainage of abscesses and placement of noncutting setons to ensure ongoing drainage. More aggressive strategies would include fecal diversion or even proctectomy. As a general rule, surgical intervention is limited and conservative for the patient with minor perianal disease, and aggressive incisions or debridements are avoided because of the potential for nonhealing of larger postsurgical wounds. Diversion is reserved for the patient with recurring septic insults or perineal soiling despite medical and limited surgical management, and proctectomy for end-stage disease unresponsive to other measures. Nearly all patients coming to surgical therapy will require perioperative nutritional support. At the time of any operative intervention, inspection of the entire bowel for skip lesions should be made, and careful documentation of the length of bowel resected and the length of small intestine remaining should be made for future reference. As a general rule, patients who maintain 100 cm of small intestine will be able to sustain themselves on oral intake, although the absorptive health of the remaining

intestine and the presence of an intact ICV can impact this significantly.

Complications

The complications of Crohn's disease frequently dictate changes in medical or surgical management strategies, indeed define the clinical behavior of the disease, and are, therefore, substantially outlined in the preceding section. Malnutrition, obstruction, fistulous disease, and electrolyte disturbances are all in this category. The most frequent complications of medical management include medication side effects, particularly with steroids and immunosuppressive agents, and progression of the disease when resistant to medical therapy. Surgical treatment can be complicated by wound infection, short bowel syndrome (see section on Short Bowel Syndrome), wound healing problems (particularly in patients on preoperative immune suppression), and fistulas, which may result from anastomotic leaks following resection. Anal incontinence can complicate advanced perianal disease or be a consequence of overly aggressive surgical approaches that compromise sphincter integrity. Given the chronicity of the illness and the frequent requirement for repeated surgical intervention and care, the surgeon often forms a close and ongoing relationship with the patient suffering from recurring and complicated Crohn's disease.

Short bowel syndrome is worthy of specific mention at the close of this section, because Crohn's disease of the small intestine can lead to this problem. A fuller discussion of the general management of short bowel syndrome in general follows later in this chapter. Overall, Crohn's disease accounts for approximately one-fourth of short bowel cases, typically because of recurring disease and repeated surgical interventions over a period of years. As mentioned previously, the syndrome is rare if at least 100 cm of adult intestinal length can be maintained.

Acute Mesenteric Ischemia

Acute mesenteric ischemia (AMI) is a devastating surgical emergency related to vascular compromise of the midgut, including the small bowel and proximal colon. The major blood vessel supplying this portion of the intestine is the SMA, and the venous drainage is through the superior mesenteric vein (SMV). In addition to the SMA, there are extensive collaterals that exist primarily from the celiac axis, and to a lesser extent from the inferior mesenteric artery, that can help protect the intestine from an acute drop in splanchnic flow. However, with a prolonged period of impaired blood flow, the bowel will become ischemic, which progresses rapidly to bowel necrosis. Unfortunately, this is a difficult diagnosis to make, and delays often result in significant bowel necrosis and an overall mortality that remains high.

Pathophysiology

There are four major etiologies for AMI. SMA embolisms usually originate from the heart and are frequently associated with atrial fibrillation. In this scenario, thrombus forms within the heart and can become dislodged. If a clot passes down the SMA, it will then lodge as the vessel narrows, oftentimes just distal to the takeoff of the middle colic artery, completely occluding downstream flow. SMA thrombosis is frequently associated with other significant vascular diseases. Patients typically will have evidence of severe atherosclerotic disease in other organ systems (i.e. associated coronary artery disease, peripheral vascular disease, chronic renal insufficiency, etc.). Patients may have a history that includes pain with eating ("intestinal angina"), food fear,

and weight loss, indicating a chronic stenosis of the SMA. If the vessel then forms an acute thrombosis, AMI may occur. In contrast to SMA embolism, SMA thrombosis usually begins at the origin of the SMA and is more likely to lead to complete infarction of the SMA territory (the entire small bowel distal to the ligament of Treitz, along with the right and proximal transverse colon). SMV thrombosis is often the result of a hypercoagulable state, such as patients with antithrombin III deficiency or a factor V Leiden mutation. Clot forms within the SMV, obstructing venous outflow. This results in venous hypertension, increased bowel wall edema, and finally, decreased arterial flow. Nonocclusive mesenteric ischemia is generally diagnosed in patients in shock, with heart failure, or on dialysis. As with SMA thrombosis, these patients often have a history of other significant atherosclerotic diseases. When patients are in severe shock, blood may be shunted away from the GI tract. Initially, this process may be beneficial, because the body shunts blood to maintain cerebral blood flow. However, if this process continues, there can be significant vasospasm of the splanchnic circulation, resulting in ischemia to both the small and large intestines. Regardless of the mechanism, prolonged ischemia (e.g., >12 hours) is likely to progress to bowel necrosis. This relatively short window highlights the need for a rapid and immediate diagnosis if we hope to impact on the high mortality of this disease.

Clinical Presentation

Classically, the pain associated with AMI is rapid in onset and severe. Despite this severe pain, the early abdominal exam is often unimpressive. This is the classic “pain out of proportion to physical exam,” and is often the reason there is a significant delay in diagnosis. The astute physician must recognize this pain pattern, especially if there are associated risk factors for mesenteric ischemia, such as atrial fibrillation or severe atherosclerotic disease in other organ systems. Unfortunately, once a patient develops physical findings of peritonitis, small bowel infarction has usually already occurred and mortality is high.

SMV thrombosis tends to have a more insidious onset. Patients may have pain for several days or even weeks before a diagnosis is made. The pain can be diffuse and nonspecific. Patients with non occlusive mesenteric ischemia (NOMI) may have minimal abdominal pain and what pain they may have is frequently overshadowed by the other complex medical problems resulting in the nonocclusive ischemia. The predominant clinical feature of NOMI is hemodynamic instability, which is the primary cause of this entity.

As with the physical findings, laboratory studies are very nonspecific. Currently, there is no lab value that is diagnostic for AMI. Unfortunately, even normal lab values do not rule out the possibility of this disease in the right clinical scenario. Although some patients may develop an elevated white blood cell (WBC) count, increased lactic acid, and a metabolic acidosis, these findings do not have to be present to pursue this diagnosis and may only be late findings suggesting bowel infarction. Waiting for both physical findings and laboratory values to become abnormal only contributes to delays in diagnosis, which negatively impacts overall survival. However, in patients with abdominal pain with a persistent metabolic acidosis, a diagnosis of AMI should be entertained.

Diagnosis

In order to save patients from this devastating problem, a rapid diagnosis must be made and a treatment plan immediately instituted. The diagnosis is ultimately made by direct visualization of the vascular tree. The gold standard is the mesenteric arteriogram. This should allow the physician to determine if the SMA is occluded

as well as to determine the status of the other mesenteric vessels. Delayed films should be taken to obtain a venous phase to determine if the SMV is thrombosed. NOMI will show associated spasm and narrowing of the vascular tree. These studies not only make the diagnosis but are critical for therapeutic planning as well. In most institutions, high-resolution CT scans have replaced mesenteric arteriogram as the initial study of choice. These studies can provide excellent visualization of the vascular tree, but have the added benefit of imaging the other intra-abdominal organs if the diagnosis of mesenteric ischemia is not confirmed. Furthermore, the CT scan can identify other ominous signs of bowel infarction, such as bowel wall thickening, pneumatosis (air within the bowel wall), or portal venous air. Treating physicians must be prepared for fluid resuscitation prior to and following the administration of IV contrast in patients with underlying renal insufficiency and shock, because this can precipitate an acute kidney injury.

Treatment

The initial treatment is rapid resuscitation and correction of any metabolic abnormalities. Frequently, antibiotics are administered because there is a high likelihood of necrotic intestine. Ultimately the primary goal of treatment is to rapidly restore blood flow to the gut, resect obviously necrotic bowel, and minimize any reperfusion injury, which may progress despite restoring blood flow. For patients with an SMA embolism, immediate embolectomy is indicated. This is done via a laparotomy, at which time the viability of the small bowel can be assessed. The SMA is isolated and an arteriotomy is performed. A catheter can then be placed directly into the artery above the clot. A balloon is then inflated and the catheter removed, pulling the clot out of the SMA. For SMA thrombosis, revascularization is often required because the SMA is often chronically narrowed by severe atherosclerotic disease. This can be done by an SMA bypass procedure or, more recently, an SMA endovascular stent. For SMV thrombosis, the primary treatment is supportive and involves prompt anticoagulation with intravenous heparin. If there is any suspicion of bowel necrosis, an exploratory laparotomy or laparoscopy must be done with the resection of any infarcted bowel. For NOMI, the treatment is directed at the underlying pathology and aggressive resuscitation efforts. Because vasospasm is a major component of this disease, drugs that induce additional spasm, such as α -adrenergic vasopressors and digoxin, should be avoided. Invasive monitoring is often necessary to optimize cardiac output and therefore mesenteric blood flow. As with SMV thrombosis, if bowel infarction is suspected, then direct visualization via laparotomy or laparoscopy is mandatory.

Once blood flow is restored, obviously necrotic bowel should be resected. Ischemic-appearing bowel can be left in situ, because this bowel may survive once the blood flow is restored. A primary anastomosis is often avoided with the plan for a second-look operation in 12 to 24 hours. At the second laparotomy, the surgeon should be able to tell which bowel has survived, resect any additional bowel that has necrosed, and restore continuity. A third look is rarely needed but could be done if clinically indicated. While waiting for the second-look procedure, the patient returns to the intensive care unit (ICU) for supportive care. If there is a mesenteric catheter in place, intra-arterial papaverine can be infused, which can relieve much of the associated vasospasm and improve blood flow to the newly vascularized intestine.

Complications

Unfortunately, patients with AMI are often quite ill, both acutely and chronically. Even under the best of circumstances, there are frequent medical and surgical complications, including respiratory failure, renal

failure, intra-abdominal infections, and anastomotic breakdown. A prolonged ICU stay may be necessary. These problems are often exacerbated by the many comorbidities these patients tend to have. Furthermore, once there is bowel infarction, these complications are often more severe and devastating. Frequently, there is a large amount of necrotic small bowel. When this occurs, the surgeon and the patient's family can be faced with difficult choices, because survival may be predicated on complete removal of the small bowel, resulting in short bowel syndrome. For elderly patients with significant comorbidities, survival under these circumstances is unlikely and the surgeon, after intraoperative consultation with the patient's family, may choose to close the abdomen and forgo further therapy. Overall mortality from AMI remains high, with survival limited to those with a rapid diagnosis and treatment plan.

Small Bowel Tumors

A variety of tumors can arise from the epithelial and mesenchymal components of the small intestine. Tumors are much less common in the small intestine than in the colon and rectum, despite the greater length and absorptive surface area of the small bowel possibly because of the decreased transit time, lower bacterial concentration, and more dilute contents. Small bowel tumors may present with obstructive symptoms, bleeding, or symptoms of metastatic disease. They may also act as lead points for intussusception. Diagnosis is most commonly made by contrast evaluation, enteroclysis, or CT enterography, in particular.

Endoscopic evaluation of the duodenum and proximal jejunum, as well as the terminal ileum, has also been used to diagnose these lesions. Until 2003, endoscopic evaluation of the intervening small intestine has been difficult, often requiring specialized instruments, which are tedious to employ, or operative assistance. Capsule endoscopy has emerged as a technology that may assist greatly in the visualization of small bowel lesions, including tumors. With this technique, the patient swallows a capsule-sized device equipped with light-emitting diodes, batteries, and a complementary metal-oxide-semiconductor chip that transmits two images per second to a unit worn on the waist, where images are stored for later downloading and interpretation. Early experience with this technology has demonstrated its potential to document small bowel pathology, including the presence of otherwise occult tumors, in a minimally invasive fashion. A major drawback of the technique is inability to perform biopsies or therapeutic interventions. Double balloon enteroscopy, a technique in which a balloon-fitted endoscope and a balloon-fitted overtube are used to repetitively accordion the small intestine in an antegrade (per os) and/or retrograde (transanal) fashion, has also been useful in visualizing up to two-thirds of the small intestine, including sections otherwise inaccessible to more standard endoscopic approaches.

Benign Tumors

Benign small intestinal tumors are much more common than malignant lesions. Most are asymptomatic. Both sexes are equally affected, with a peak incidence in the sixth decade.

The most common of these lesions have traditionally been referred to as "leiomyomas", which occur most commonly in the jejunum. Many of these lesions, which can occur anywhere in the digestive tract, are on the benign end of a spectrum of mesenchymal tumors of the GI tract and are now referred to as GISTs (Figure 14-7). These lesions arise from the interstitial cells of Cajal. Lesions in this category can be diagnosed by an immunohistochemical determination of their expression of the c-kit proto-oncogene protein, also known as

CD117. Benign lesions in this category show fewer mitoses than their malignant counterparts, generally are of smaller size, and lack features such as necrosis, nuclear pleomorphism, and invasive or metastatic behavior.



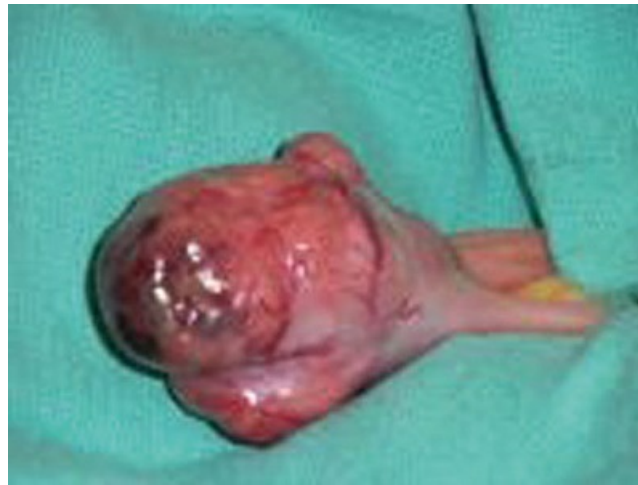

Figure 14-7 Operative photograph of a small bowel gastrointestinal stromal tumor arising from the antimesenteric border of the intestine.

Other nonepithelial, benign small bowel lesions may include lipomas, hemangiomas, hamartomas, lymphangiomas, and neurogenic tumors such as schwannomas and neurofibromas. Lipomas are more common in men and occur most commonly in the duodenum or ileum. Hemangiomas are an important potential cause of occult bleeding and constitute 5% of benign small bowel lesions. These lesions are often multiple, as can be seen in Osler-Weber-Rendu syndrome. Capsule enteroscopy may offer particular promise in delineating hemangiomas, given their potential for multiplicity and the fact that they do not show up on standard contrast studies. For actively bleeding lesions, angiography may also be useful. Hamartomas are usually isolated and typically asymptomatic. They can be a cause of bleeding or intussusception, particularly in the pediatric population. Multiple hamartomas may be seen in association with Peutz-Jeghers syndrome, an autosomal dominant trait also associated with mucocutaneous hyperpigmentation.

Epithelial benign lesions of the small intestine include tubular, villous, and Brunner's gland adenomas. Brunner's gland adenomas occur primarily in the duodenum and are usually asymptomatic, as are most tubular adenomas. Adenomas with villous histology are more likely to harbor malignancy (overall risk 30%—increasing with lesion size), and should be excised for this reason. Duodenal carcinoma of the periampullary region, typically arising from a preexisting benign adenoma, is the most common malignancy affecting individuals with familial polyposis after proctocolectomy, and the duodenum and papilla should be kept under endoscopic surveillance in patients with this diagnosis.

Benign small bowel tumors typically have an indolent or incidental presentation. As the tumor enlarges, it can cause obstruction or prolapse distally, causing intussusception. Adenomas and submucosal lesions can have mucosal ulceration as they outstrip their blood supply, which can lead to GI bleeding. Less commonly, the tumor can enlarge extraluminally and cause a palpable abdominal mass, intra-abdominal bleeding, or even perforation.

Malignant Tumors

A variety of malignant tumors can affect the small intestine, although these constitute only 2% of all GI tract malignancies. Overall, malignant tumors are slightly more common in males than in females, and the average age at presentation is in the sixth decade.

Adenocarcinomas

Adenocarcinomas account for approximately half of all small intestinal malignancies. They are most common in the duodenum, with decreasing incidence as one moves distally in the small bowel. Obstruction, often associated with weight loss, is the most common presentation. Small intestinal obstruction in the absence of hernia or prior abdominal surgery and associated adhesions should heighten one's concern that a small intestinal neoplasm may be present. Occult bleeding and anemia may also be noted. In a younger individual, occult small intestinal bleeding is frequently caused by small bowel neoplasia. Massive bleeding is rare. Lesions in the periampullary region may present with painless jaundice and, rarely, otherwise unexplained pancreatitis. Nearly half of small intestinal adenocarcinomas are diagnosed at the time of operation.

Surgical intervention should include wide resection of the involved bowel with margins to facilitate removal of the associated mesenteric lymphatic drainage pathways. Adjuvant therapies have little demonstrated efficacy, and 5-year survival is generally poor, in the 10% to 30% range, reflecting the tendency toward delayed diagnosis predicated on advanced, symptomatic disease. As mentioned earlier, endoscopic screening of the periampullary region in particular may allow earlier diagnosis in patients with genetic polyposis syndromes and known associated risk.

Carcinoid Tumors

Carcinoid tumors arise from the Kulchitsky cells in the crypts of Lieberkühn. These cells are part of the amine precursor uptake and decarboxylation system. They are sometimes called "argentaaffin cells" because of their histologic staining characteristics. Malignant behavior correlates with lesion size; metastasis occurs in only 2% of patients with primary tumors <1 cm in size, but in 90% of those with primary tumors larger than 2 cm. Between 40% and 50% of all GI carcinoids originate in the appendix, with the small intestine being the second most common GI site. Small intestinal carcinoids are most common in the ileum and may be multicentric in as many as 30% of patients.

Obstruction is the most common presenting finding in patients with small intestinal carcinoid. This is usually not due to the size of the primary lesion, but rather due to an intense desmoplastic reaction that characteristically occurs in the adjacent bowel mesentery. Bleeding and intussusception are less common. Many patients experience nonspecific symptoms including anorexia, fatigue, and weight loss. The diagnosis is often made at laparotomy. Surgical treatment consists of a wide excision of the bowel and adjacent mesentery, which may require right hemicolectomy with terminal ileal lesions. If resectable liver metastases are noted at the time of operation, they should also be removed.

The carcinoid syndrome is a complex of manifestations that metastatic intestinal carcinoids may demonstrate. Episodic cutaneous flushing (especially of the head and trunk), bronchospasm, intestinal cramping and diarrhea, vasomotor instability, pellagra-like skin lesions (due to diversion of tryptophan from niacin synthesis to the formation of serotonin and other 5-hydroxyindoles), and right-sided valvular heart disease may be seen (Figure 14-8). These attacks may be spontaneous or may be triggered by exertion, excitement, alcohol, anesthesia, or tumor manipulation. These manifestations are related to the production of

5-hydroxytryptamine (serotonin) by the tumor. This substance is degraded on delivery to the liver via the portal vein into 5-hydroxyindole acetic acid (5-HIAA), as well as other vasoactive peptides including 5-hydroxytryptophan, kallikrein, histamine, and adrenocorticotrophic hormone (ACTH). It is not entirely clear which combination of these substances is responsible for the syndrome. The liver is highly effective in clearing serotonin and its metabolites from the bloodstream when delivered via the portal vein. Thus, for the syndrome to occur, the bowel lesion must have metastasized to the liver to allow delivery to the venous circulation in a postportal location, or the primary lesion must be in another location not draining via the portal system, such as the lungs, gonads, or rectum. The syndrome is confirmed, when suspected, by a urinary measurement of 5-HIAA. Serum measurement of serotonin or chromogranin A may also be confirmatory. Treatment is via resection, when possible.

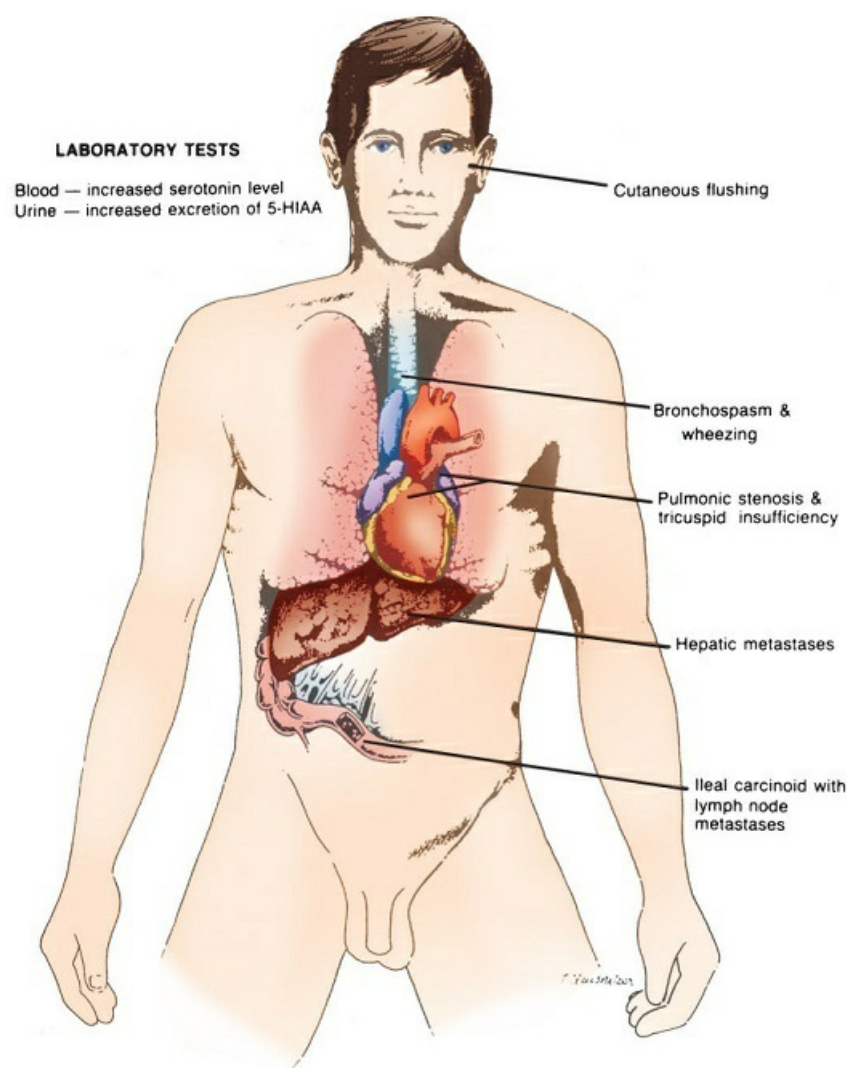

Figure 14-8 Clinical manifestations of malignant carcinoid syndrome.

Lymphoma

The small intestine is the most common site of extranodal lymphoma, although only 5% of all lymphomas are found there. Lymphoma accounts for 10% to 15% of all small bowel malignancies. Again, the fifth and sixth

decades are the periods of highest incidence. The ileum is the most common site of involvement, given the concentration of lymphoid tissue in Peyer's patches in that region. Although more commonly described in the stomach in association with chronic gastritis associated with *Helicobacter pylori* infection, mucosa-associated lymphoid tissue lymphomas may occur in the small intestine and are found in a subset of patients with small intestinal lymphoma. Although the majority of patients present with nonspecific symptoms such as vague abdominal pain, weight loss, fatigue, and malaise, up to one-fourth may present as abdominal emergencies (perforation, hemorrhage, obstruction, and intussusception). Nodularity and thickening of the bowel wall can be seen on contrast studies or CT scan, often with associated mesenteric adenopathy on CT. When diagnosed on imaging, patients generally undergo chemotherapy and sometimes radiation, which can rarely lead to intestinal perforation from tumor lysis. Median survival exceeds 10 years. When patients present with a surgical emergency, surgical resection is usually accomplished, often with subsequent chemotherapy and/or radiation, depending on the type of lymphoma and stage of disease; however, 5-year survival is in the 20% to 40% range.

Gastrointestinal Stromal Tumors

As mentioned earlier, most mesenchymal tumors of the GI tract, formerly referred to as "leiomyosarcomas" if malignant, are now referred to as GIST lesions. They can have a spectrum of clinical behaviors from benign to malignant, may occur anywhere in the GI tract, have a peak incidence in the sixth decade, and can present with obstruction, bleeding, or perforation. GIST lesions universally exhibit c-kit protein expression, as noted earlier in the discussion of benign tumors. Malignant mesenchymal lesions that do not exhibit this expression may still be classified as true leiomyosarcomas. Small bowel GISTs appear to have a worse prognosis than similar lesions of the esophagus and stomach. Wide excision with adjacent mesentery is performed, and malignant behavior is predicted from mitoses, evidence of invasive behavior, and tumor necrosis. Overall, approximately 50% of patients will demonstrate recurrence within 2 years. For patients with metastatic GIST lesions, impressive responses may be seen with imatinib, a tyrosine kinase inhibitor (TKI) also used in patients with chronic myelogenous leukemia. This agent may also be used as neoadjuvant treatment in patients presenting with advanced disease. As patients become refractory to or intolerant of imatinib, they can be transitioned to another TKI such as sunitinib or one of half a dozen other TKIs.

Congenital Abnormalities

Meckel's Diverticulum

Significance and Incidence

Meckel's diverticulum is the most common congenital anomaly of the small intestine and represents a remnant of the embryonic vitelline, or omphalomesenteric, duct. It is present in approximately 2% of the population, is twice as common in males, has two types of mucosae, and is typically located within 2 ft of the ICV ("rule of twos"). Symptoms caused by Meckel's diverticula are rare, and are increasingly so as the patient harboring the diverticulum ages. Accordingly, symptoms may develop in 5% of infants harboring the diverticulum, in only 1.5% of individuals at age 40, and extremely rarely in elderly patients, with an overall lifetime risk of symptomatic disease in not more than 4% of the affected population.

Anatomy

Meckel's diverticula result when there is incomplete obliteration of the vitelline duct, which arises from the midgut and typically closes between the 8th and 10th week of gestation. The diverticulum arises from the antimesenteric border of the ileum, usually within 60 cm (2 ft) of the ICV (Figure 14-9). Its blood supply is from the vitelline vessels, arising from the ileal blood supply.

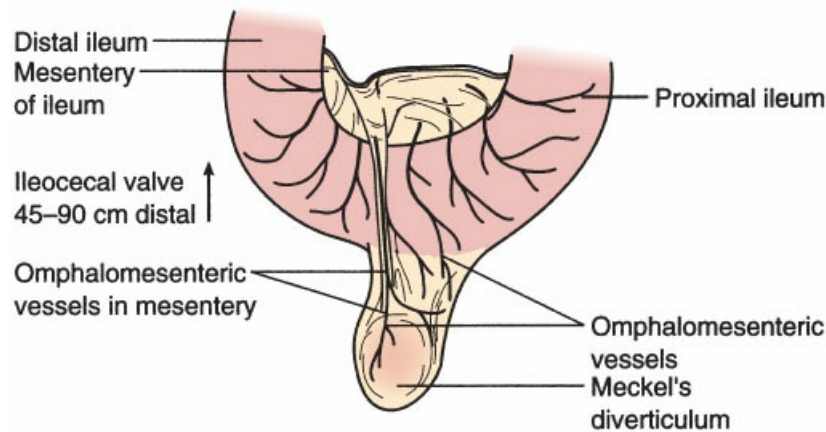

Figure 14-9 Anatomy of Meckel's diverticulum.

Pathophysiology

The cells lining the vitelline duct have pluripotent capabilities. As a result, it is not uncommon to find heterotopic mucosa within the diverticulum. The most common type of such mucosa is gastric (50%). Less frequently, pancreatic, duodenal, and colonic mucosa may be found in the diverticulum. Gastric mucosa in particular, because of its capacity to produce acid in direct proximity to small bowel mucosa, may cause ulceration of the adjacent small intestinal mucosa and may also cause hemorrhage. Benign tumors including lipomas, leiomyomas, neurofibromas, and angiomas have been described in diverticula as well. Such tumors may act as a lead point for intussusception and bowel obstruction.

Persistence of the vitelline duct itself can also cause a variety of problems. If there is complete persistence, a sinus from the umbilicus to the ileum may result, presenting as an enteric fistula at the umbilicus itself. If the umbilical end of the duct remains only patent, an umbilical sinus may result. If the duct obliterates but leaves a fibrous cord remnant, this remnant may act as a point of fixation of the small intestine to the abdominal wall and facilitate bowel obstruction. The diverticulum may also become occluded with fecal material and become inflamed, presenting in a manner very similar to acute appendicitis.

Clinical Presentation and Evaluation

The most common presenting illnesses related to Meckel's diverticula include obstruction, hemorrhage, inflammation, and umbilical fistula. Hemorrhage presents with bright red or maroon blood per rectum, is usually painless, and is most common in infants under 2 years of age. Diagnosis can be made 90% of the time with radionuclide scanning using technetium-99m pertechnetate, which is taken up by the ectopic gastric mucosa and delineates the presence of the diverticulum. The positivity of this test may be enhanced by cimetidine or pentagastrin administration, but this is not usually required.

Intestinal obstruction can occur because of volvulus of the small bowel around the diverticulum, or the

constrictive effect of a mesodiverticular band. Intussusception may also occur, with the diverticulum acting as a lead point. The latter may present with a palpable right-sided mass and the passage of “currant jelly” stool. Air or contrast enema, particularly in the pediatric population, can facilitate reduction of the intussusception in the acute setting if no bowel compromise has evolved, but subsequent resection of the diverticulum and release of any fibrous attachments should be accomplished to prevent recurrence.

Diverticulitis closely mimics acute appendicitis, and hence a Meckel’s diverticulum should be considered if a patient, especially a younger one, is being explored for suspected appendicitis and is found to have a normal appendix. Less common complications can include iron deficiency anemia, malabsorption, foreign body impaction, perforation, and incarceration in a hernia (Littre’s hernia), including inguinal, femoral, and umbilical hernias.

Differential Diagnosis

Acute appendicitis, SBO from other causes, and regional enteritis present similarly to, and are more common than, disease related to Meckel’s diverticulum. Lower GI bleeding, except in the very young patient, is much more commonly caused by other pathologies, including diverticular disease of the colon and angiodysplastic lesions. Meckel’s diverticulum is accordingly appropriately considered in small children presenting with lower abdominal pain, obstruction, lower GI bleeding, or umbilical drainage, and should be regarded as a consideration of secondary priority in older patients, in whom other pathologies are far more likely. Studies oriented toward the identification and exclusion of such processes, particularly in the older patient, may help in excluding more common pathologies and may include endoscopic and contrast studies of the GI tract. Patients with acute obstructive and inflammatory presentations dictating surgical intervention will typically have the diagnosis established at surgery. Patients with atypical, subacute presentations and negative workup for other processes may benefit from Meckel’s scans, small bowel contrast studies, or even laparoscopy to establish the diagnosis.

Treatment

Resection of the diverticulum is curative and appropriate for the patient presenting with complications related to it. When the diverticulum is broad based, segmental bowel resection may be required to adequately remove all ectopic tissue. Laparoscopic resection is a safe option when a Meckel’s diverticulum is found to be the source of disease during laparoscopic exploration for suspected appendicitis or obstruction. There is continued controversy regarding the most appropriate management when an asymptomatic diverticulum is found incidentally at the time of surgery for other purposes. In the younger patient, especially, the low morbidity of resection may be justified as a preventive measure. However, this potential benefit is small and clearly diminishes as the patient ages and the likelihood of symptomatic disease decreases. Settings in which resection may be considered in patients outside the pediatric age range include when the diverticulum has a narrow base, when a mesodiverticular band is present, or when heterotopic tissue is evident. Incidental resection may also be appropriate in patients with hostile abdomens who would be difficult to reexplore, for example, in the setting of multiple adhesions and recurring SBO or pending radiation therapy. Ideally, the base of the diverticulum is closed transversely so as to minimize luminal narrowing.

Malrotation

Intestinal malrotation is caused by the abnormalities of rotation and fixation of the intestinal tract between the 4th and 10th weeks of gestation. The initial 90° counterclockwise rotation of the midgut places the duodenum in the retroperitoneum, behind the superior mesenteric vessels. The later 180° counterclockwise rotation of the midgut places the cecum in the right lower quadrant and the transverse colon-draped anterior to the superior mesenteric vessels. When these two turns are incomplete or not made at all, a variety of anatomic abnormalities can exist. Although these may be asymptomatic or present at any age, the most common manifestation is midgut volvulus in an infant with an incomplete rotation. The proximal midgut fails to rotate beyond the midline, remaining to the right of the superior mesenteric vessels, with the duodenum covered anteriorly by Ladd's bands. The distal midgut also rotates only 90° to 180°, and the cecum becomes fixed to the abdominal wall in the right upper quadrant, near the duodenum. Although the Ladd's bands themselves may cause a mild degree of obstruction, more serious problems occur because the beginning and end of the small intestine are fixed only in the right upper quadrant by the duodenum, the cecum, and their mesentery. This allows the small bowel to twist spontaneously around its mesentery into the surgical emergency known as *small bowel volvulus*. Like other types of volvulus, this impedes the venous and then arterial blood flow to the small intestine, rapidly leading to ischemia and necrosis. Early symptoms include bilious emesis, with progression to distention, tenderness, and shock being late findings on account of irreversible necrosis. The quickest, most accurate, and most common method of evaluation for midgut volvulus is a radiographic upper GI series. Once identified, midgut volvulus is treated by emergent laparotomy, with detorsion of the bowel, division of the Ladd's bands, broadening of the mesentery, and placement of the small intestine on the right and colon on the left side of the abdomen. Appendectomy is usually performed, as the appendix would lie in the left upper quadrant with the cecum, making a later case of appendicitis difficult to diagnose. Malrotation that does not present with volvulus can be difficult to diagnose, especially in adults. These cases are approached on an individual basis, with surgical decision making based on the anatomic abnormality and the patient's symptoms.

Short Bowel Syndrome

Short bowel syndrome, sometimes referred to as "short gut," is defined as <180 cm of in-continuity small intestine in an adult. This is usually the result of one or more small bowel resections, for example from Crohn's disease, multiple SBOs, ischemia, necrotizing enterocolitis, midgut volvulus, or strangulation in a hernia. The effect of the resection(s) depends on the degree of absorption of nutrients and fluid within the remaining gut. In response to a loss of length, the human gut responds with dilation and an increase in villous height. In some cases, increased intake may be all that is required to maintain nutrition. Although the ileum may adapt to absorb more nutrients, loss of the terminal ileum results in a permanent loss of absorption of vitamin B₁₂ and bile salts. An intact colon and ICV increases the absorptive capacity of the small bowel. Patients with <60 cm of small intestine with an intact colon and ICV, or with <100 cm without a colon and ICV, will often require total parenteral nutrition (TPN). TPN has many risks (e.g., line sepsis, hyperglycemia, hepatic injury, gallstones, venous access complications), and a long-term strategy of dietary modification and supplementation as the gut adapts is preferable. In patients with long-term intestinal failure, small bowel transplantation or an intestinal lengthening procedure may provide relief from TPN. Lengthening may be accomplished by dividing the bowel down its length, leaving one-half of the mesentery and terminal vessel

branches on each side, and then anastomosing the ends (Bianchi procedure). Alternatively, staggered perpendicular double staple lines can be fired into the bowel from each side, creating an elongated shape out of the cylinder of bowel (serial transverse enteroplasty procedure). Overall, short bowel syndrome is a devastating problem, with therapy aimed at providing a good quality of life for these unfortunate patients.

DISEASES OF THE APPENDIX

Acute Appendicitis

Significance and Incidence

Acute appendicitis is the most common emergent surgical illness, affecting approximately 6.7% of females and 8.6% of males. The majority of patients are between the ages of 5 and 35 and typically present in the first 24 to 48 hours of illness. Atypical presentation and delayed diagnosis are more common in children and the elderly, nearly doubling the risk of perforation.

Anatomy

The vermiform appendix is located in the right lower quadrant at the confluence of the taenia coli on the cecal apex. It can be in a variety of positions in relation to the cecum, including in a retrocecal position. The location of the appendix determines the location of tenderness as the disease progresses. The appendiceal artery travels in the mesoappendix and originates from the ileocolic artery. The appendix is lined by columnar epithelium and is rich in lymphatic follicles, which are most numerous in people between 10 and 20 years of age. Individuals in this age group may harbor as many as 200 such follicles in the organ. The presence of this lymphatic tissue correlates closely with the predominant ages affected by acute appendicitis. In the United States, approximately 10,000 deaths per year are attributable to diseases of the appendix.

Pathophysiology

Acute appendicitis develops as a consequence of obstruction of the appendiceal lumen. Lymphoid hyperplasia, seen in 60% of patients with appendicitis, is the most common etiology of luminal obstruction. An accumulation of fecal material, or fecalith, is noted histologically in 35% of patients. Viral illnesses that elicit lymphoid hyperplasia are a frequent prodrome to the onset of appendicitis in the young. As the appendiceal lumen becomes compromised, mucus secretion by the epithelium leads to a distension of the appendix distal to the narrowed lumen, with eventual compromise of venous outflow as the organ becomes increasingly turgid, and ultimately, ischemic. Necrosis and bacterial proliferation in the stagnant, ischemic environment may supervene. Bacterial toxins can lead to further mucosal damage. As the swelling, infection, and ischemia progress, they may become transmural and lead to gangrene and perforation in up to 20% of cases. If perforation occurs, the resulting peritonitis may be walled off by omentum or other adjacent visceral structures. Diffuse peritonitis can also develop if the process is not localized, as may more frequently be the case in younger children who lack well-developed omentum. If the process is not controlled, the spread of infection into the portal system via the venous effluent (pyelephlebitis) may result, giving rise to air in the portal system or liver abscesses.

Clinical Presentation and Evaluation

The above-mentioned pathophysiology correlates closely with the historical pattern of pain classically described by the patient with acute appendicitis. Initial discomfort is caused by luminal distension and is perceived as poorly localized, periumbilical pain, consistent with the midgut origin of the appendix and its corresponding pattern of autonomic innervation. As the disease progresses to the point of transmural inflammation, irritation of the adjacent parietal peritoneum occurs, which is innervated somatically rather than autonomically, and is perceived in a localized fashion at the point of irritation, most commonly in the right lower quadrant. The initial pain may be associated with anorexia, nausea, and, in some cases, vomiting. Repetitive vomiting and diarrhea may be harbingers of a mimicking illness such as gastroenteritis. Low-grade fever and leukocytosis are common, but not universal, and may be more pronounced as the disease progresses.

On examination, the patient will classically exhibit tenderness in the region of McBurney's point, located one-third of the distance from the anterior superior iliac spine to the umbilicus. If the appendix lies inferior to the cecum, pain on rectal and/or pelvic examination may also be present. The signs of peritoneal irritation including rebound tenderness, percussion tenderness, and, in advanced cases, involuntary guarding and hyperesthesia, may be present. Pain in the right lower quadrant on palpation of the left lower quadrant (Rovsing's sign) is another sign of a focal right lower quadrant process, as is perceived pain in that area with gentle movement such as heel tap or, historically, jostling during transport. Other physical signs that may be present, depending on the position of the appendix, may include pain with right hip extension (psoas sign), which suggests an inflamed retrocecal appendix lying against the iliopsoas muscle, and pain with passive rotation of the flexed right hip (obturator sign), suggesting inflammation adjacent to the obturator internus muscle in the pelvis.

If the appendix perforates, there may be temporary improvement in visceral pain due to decompression of the turgid organ, but increasing peritonitis soon follows. Peritonitis becomes more likely as the duration of symptoms extends beyond 24 hours and may be associated with high fever and leukocytosis with left shift.

In the pregnant patient, the appendix is often displaced into a more cephalad position and may confuse the diagnostician. The leukocytosis of pregnancy may further confuse the picture. A high level of suspicion is warranted in this setting, because progression to perforation and peritonitis is associated with a fetal death rate of 35% or more. When pregnant patients are taken to surgery, the displaced position of the appendix must be taken into consideration when making the incision.

Radiologic studies may aid in the diagnosis of acute appendicitis, particularly in atypical settings. Plain abdominal films are rarely helpful, although a right lower quadrant fecalith may be seen in a minority of cases and supports diagnostic suspicion. Barium enema has been used historically, with nonvisualization of the appendix being interpreted as presumptive evidence of luminal obstruction and possible appendicitis, but there is a 10% to 15% false-positive and false-negative rate with this study. More recently, ultrasound has been found to be quite sensitive, with the classic finding being the presence of a noncompressible tubular structure with corresponding focal tenderness in the right lower quadrant. As in all ultrasonic examinations, the quality of the exam depends both on the technician and on the interpreting physician's experience with interpretation. CT can also provide evidence for the diagnosis and help exclude other confounding pathology. Findings on CT scan may include distension of the appendix, fecalith identification, nonfilling of the appendix with enteral contrast, inflammatory changes in the surrounding fat, abscess formation, and free fluid (Figure 14-10). In the patient with fairly classic symptoms and findings, additional tests such as these are unnecessary and

not cost-effective. However, in the setting of less typical findings, such studies can be useful in guiding therapy.

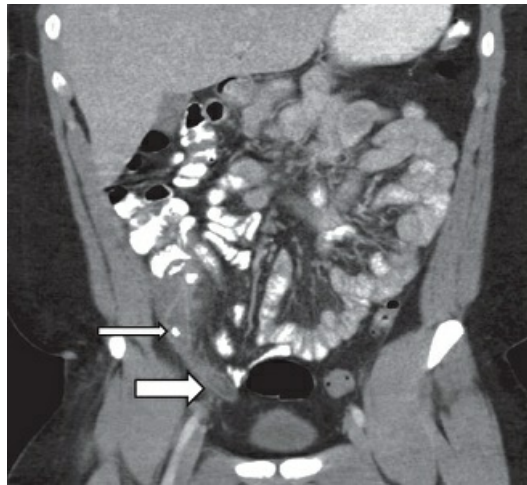

Figure 14-10 Computed tomography scan showing a distended appendix with a thickening of the wall at the tip (*large arrow*) and a fecalith in the appendiceal lumen (*small arrow*).

Differential Diagnosis

The differential diagnosis of right lower quadrant pain includes a variety of enteric, urologic, musculoskeletal, and gynecologic conditions. Common entities that may mimic acute appendicitis include pelvic inflammatory disease, pyelonephritis, gastroenteritis, inflammatory bowel disease, endometriosis, ovulatory pain (Mittelschmerz), and ruptured or hemorrhagic ovarian cyst. Meckel's diverticulitis, cecal or sigmoid diverticulitis, acute ileitis, cholecystitis, and perforated peptic ulcer disease may also have features similar to those of appendicitis in some settings. It is particularly important to consider and exclude entities in the differential diagnosis that are managed nonoperatively, which may include urinary tract infections or stones, hepatitis, pelvic inflammatory disease, right lower lobe pneumonia, and ovulatory or menstrual pain. Conversely, in cases of diagnostic uncertainty, close observation and/or operative intervention may be necessary to prevent progression of appendicitis into its more advanced and complicated stages. Accordingly, it has traditionally been deemed appropriate to find a normal appendix in 10% to 20% of explored patients, but exploration minimizes the chance of missing a progressing appendicitis until it has reached the point of perforation. With increased use of the CT scan in equivocal cases, the incidence of false-positive appendicitis should be reduced to 5%. This must be discussed with the patient during the informed consent process.

Given the above-mentioned differential diagnosis, all patients should have a careful history taken and a physical examination performed to exclude confounding illnesses. A careful urinary and gynecologic evaluation especially should be included. Laboratory studies including a complete blood count with differential and a urinalysis should be routinely carried out. Abdominal films, chest radiography, and more advanced studies such as CT or ultrasound should be used selectively when they will impact patient management by excluding other pathology or documenting disease that the clinician suspects but cannot confirm. A CT scan may also be helpful in determining the presence of an abscess or phlegmon that may be better initially treated nonoperatively, especially when symptoms have been present for several days.

Treatment

Appendectomy is the primary treatment for acute appendicitis. Appropriate preoperative preparation should include intravenous fluid resuscitation and antibiotic coverage suitable for colonic flora. A second-generation cephalosporin, broad-spectrum penicillin, or a combination of a fluoroquinolone and anaerobic coverage with metronidazole are the frequently employed antimicrobial strategies. If the appendix has not ruptured, antibiotics may be discontinued within the first 24 hours postoperatively. If frank peritoneal perforation and contamination or abscess are found, antibiotics are typically continued until the patient is afebrile, has a normal WBC count, and has regained GI function.

Once the decision to operate has been made, it should be accomplished expeditiously, because the possibility of perforation increases after the first 24 to 48 hours of illness. Appendectomy may be appropriately accomplished either via an open or laparoscopic approach. The former is commonly done through a muscle-splitting incision centered on McBurney's point in the right lower quadrant. If the patient presents with more advanced peritonitis and/or significant diagnostic uncertainty, a lower midline incision may be more appropriate to allow wider access to the peritoneal cavity because wider resection may need to be accomplished. Laparoscopic appendectomy is also a well-attested option. In most series, it has been associated with slightly less postoperative pain and lower wound infection rates than standard appendectomy. Conversely, some early studies have suggested higher postoperative abscess rates with laparoscopy in perforated appendicitis. Equipment costs, particularly if a stapler is used to control the appendiceal base, make it typically more expensive than standard appendectomy. Laparoscopy may be a particularly attractive option in the setting of diagnostic uncertainty, because it allows inspection of the peritoneal cavity before committing to a given operative exposure. If the appendix is normal with either open or laparoscopic evaluation, possible confounding pathology should be sought for and excluded. Typically, this would include inspecting the gynecologic organs, the terminal ileum for Meckel's diverticulum or Crohn's disease, and inspecting or palpating the sigmoid, gallbladder, and right colon for pathology that would explain right-sided abdominal complaints. To avoid future diagnostic confusion, the appendix should be removed.

Nonoperative management of appendicitis has become more acceptable over the past decade with several trials and systematic reviews to support the safety of this treatment approach. In the majority of trials, the patients are treated with a course of antibiotics. Results show that 70% to 90% of patients successfully avoid appendectomy, with 10% failing early and another 20% developing recurrent symptoms in the first year. Patients with a fecalith are more likely to have complicated appendicitis and should not be considered for nonoperative management, along with the elderly and chronically ill.

Occasionally, the patient presenting with advanced findings may be found to have a palpable mass on examination and corresponding localized abscess on CT or ultrasound. Such patients may be treated nonoperatively with percutaneous radiologic drainage of the abscess and antibiotics. The subject of subsequent interval appendectomy is controversial; historically this has been advised at a 6-to 8-week interval after the acute episode to prevent recurrent appendicitis and rule out neoplasm as a cause of the index appendicitis. More recent evaluations of this strategy have documented that most patients do not go on to have recurrent acute appendicitis, and in view of this, so-called interval appendectomy may not be necessary. If this strategy is employed, it is recommended that patients over 40 have a colonoscopy.

Complications

Postoperative wound infection is the most common complication of appendectomy. Pelvic abscess is not uncommon, particularly when there has been frank perforation and peritoneal soilage. Fecal fistula can also be seen and should raise the concern of Crohn's disease at the cecal base. If, in the setting of advanced inflammation, the surgeon is not careful to clearly delineate the appendiceal base, appendiceal remnants may be left and be a source of recurrent problems, stump appendicitis, in rare instances. In settings of significant contamination, wound infection can be minimized by leaving the skin open to heal by secondary intention or delayed primary closure (see Chapter 7).

Incidental Appendectomy

Appendectomy done at the time of another surgical procedure is known as an *incidental appendectomy*. Although a common procedure in decades past, this practice has fallen out of favor over the past decade. Incidental appendectomy adds minimal risk to the planned surgical procedure; however, multiple studies have showed minimal benefit.

Appendiceal Tumors

Appendiceal tumors may include carcinoid, carcinoma, and mucocoele. Carcinoid tumors of the appendix account for approximately half of GI carcinoids. The vast majority of appendiceal carcinoids are benign, although they can be a source of luminal obstruction and appendicitis. Lesions <2 cm in size are usually treated adequately by simple appendectomy. As the size of the carcinoid increases, the possibility of malignancy and lymphatic spread also increases. For lesions larger than 2 cm in diameter, a right hemicolectomy to allow wider removal of the lymphatic drainage pathway is accordingly recommended.

Mucocoeles are often a consequence of luminal obstruction and may be related to the underlying carcinoma of the appendix, which constitutes <1% of all appendiceal disease. The symptoms of acute appendicitis are often associated with these lesions at presentation. Patients who have unusual or unexpected findings at the time of surgery may have such underlying neoplasia, and an oncologic resection (right hemicolectomy) should be considered if the suspicion warrants. Perforated mucocoeles and carcinomas, and some such lesions that have not grossly perforated, may be associated with pseudomyxoma peritonei (accumulations of gelatinous fluid within the peritoneal cavity, "jelly belly") either at the time of presentation or during subsequent follow-up. The overall cure rate for appendiceal adenocarcinoma is in the 50% to 60% range at 5-year follow-up.

SUGGESTED READINGS

- Azagury D, Liu RC, Morgan A, et al. Small bowel obstruction: a practical step-by-step evidence-based approach to evaluation, decision making, and management. *J Trauma Acute Care Surg.* 2015;79(4):661–668.
- Di Saverio S, Birindelli A, Kelly MD, et al. WSES Jerusalem guidelines for diagnosis and treatment of appendicitis. *World J Emerg Surg.* 2016;11:34–59.
- Harnoss JC, Zelenka I, Probst P, et al. Antibiotics versus surgical therapy for treatment of uncomplicated appendicitis: systematic review and meta-analysis of controlled trials (PROSPERO 2015:

- CRD42015016882). *Ann Surg*. 2017;265(5):889–900.
- Strong S, Steele SR, Boutrous M, et al. Clinical practice guideline for the surgical management of Crohn's Disease. *Dis Colon Rectum*. 2015;58(11):1021–1036.
- Zielinski MD, Haddad NN, Choudry AJ, et al. Multi-institutional, prospective, observational study comparing the gastrograffin challenge versus standard treatment in adhesive small bowel obstruction. *J Trauma Acute Care Surg*. 2017;83(1):47–54.

Sample Questions

Questions

Choose the best answer for each question.

1. A 31-year-old woman presents with complaints of progressively severe vomiting and right lower quadrant pain since yesterday and reports a loss of appetite the evening before that. She awoke yesterday morning with nausea, which led to vomiting and the development of the right lower quadrant pain over last night. The pain has become more severe and is exacerbated by movement but unrelieved by the vomiting, which has reduced since yesterday. She is sexually active and had a normal menses 2 weeks previously. She has had similar pains in the past but never this persistent or severe. Otherwise, she has been previously healthy except for an open myomectomy for menorrhagia in her 20s.

She is lying quietly on the stretcher and appears ill and listless. Her temperature is 100.4°F (38.0°C), her pulse is 91 beats/min, her respiratory rate is 24, and her BP is 125/60 mm Hg. Her abdomen has reduced bowel sounds, is mildly protuberant, and is tender with fullness and positive peritoneal signs in the right lower quadrant. Pelvic and rectal exams are tender on the right side but otherwise unremarkable. Her WBC is 13.7, her basic chemistry panel is within normal limits, her urinary β -HCG is negative, and her urinalysis unremarkable.

The next best step is to

- A. admit her for observation and intravenous broad-spectrum antibiotics.
 - B. obtain abdominal and pelvic ultrasonograms.
 - C. obtain an abdominal and pelvic CT scan.
 - D. perform a diagnostic laparoscopy.
 - E. perform an open appendectomy through a McBurney's incision.
2. At surgery on the patient in Question 1, a perforated necrotic appendix is found with a fecalith free in the right lower quadrant. The base of the appendix is healthy and an appendectomy can be performed with irrigation of pus and feculent fluid. Incidentally, a wide-based, soft, 6-cm long diverticulum is found approximately 50 cm from the ICV.

The most correct statement is that such a diverticulum

- A. is usually located at the ileocejal junction.
- B. may contain heterotopic pancreatic tissue rather than gastric mucosa.

- C. should be removed to prevent future symptoms.
 - D. should not be removed because the field is infected by the appendix.
 - E. would have been expected to become symptomatic in childhood.
3. The patient in Question 2 does well after surgery, and on postoperative day 2 (POD 2), has a WBC of 6.4 and has been afebrile for 24 hours. She is discharged home with pain medication and a follow-up appointment for the following week. On POD 7, she calls you to report that she is again febrile at 100.4°F (38.0°C). She feels well apart from some pelvic pain with urination.

You tell her that

- A. because of the postoperative inflammation, she probably now has Meckel diverticulitis and should come to the emergency room.
 - B. mild fevers are not unusual after surgery and you will see her next week.
 - C. she may have a pelvic abscess and you will arrange immediate blood tests and a CT scan.
 - D. she probably has a urinary tract infection and you will call in a prescription for an appropriate antibiotic.
 - E. you will call in a prescription for a broad-spectrum antibiotic for a possible infection and see her next week.
4. A 49-year-old man presents with 3 days of vomiting large amounts of liquid green material. He is 1 year s/p laparoscopic mesh repair of an epigastric hernia and has been completely healthy, active, and without any medications since. On exam, he appears tired and ill. He is afebrile and normotensive but mildly tachycardic with a slightly distended, quiet, and nontender abdomen. His laparoscopic wounds are nearly imperceptible and, except for dry mucus membranes, his exam is otherwise unremarkable. His WBC is 12.3K, and his hemoglobin is 15.1.

In his blood chemistries, the metabolic disturbance LEAST likely to be seen is

- A. acidosis
 - B. hypocalcemia
 - C. hypochloremia
 - D. hypokalemia
 - E. uremia
5. For the patient in Question 4, which radiographic exam should you first order?
- A. Abdominal ultrasound
 - B. CT scan of the abdomen and pelvis with rectal contrast
 - C. Magnetic resonance imaging (MRI) of the abdomen
 - D. Supine and upright abdominal x-ray
 - E. Upright chest x-ray

Answers and Explanations

1. Answer: C

At this point, the differential diagnosis still includes R tubo-ovarian pathology, both appendicitis and an appendiceal phlegmon or abscess, and less common infectious etiologies. Because several of these would be managed by admission for antibiotics and possibly drainage rather than surgery, establishing a diagnosis is desired before operative intervention. Although ultrasonograms image the pelvic organs well and avoid ionizing radiation, they are less likely to clearly differentiate appendicitis from an appendiceal abscess. This is especially true in heavier, nonpediatric patients. For more information on this topic, please see the sections on Acute Appendicitis.

2. Answer: B

Although it is correct that this Meckel diverticulum need not be removed, that is because a symptomatic wide-based Meckel has a miniscule chance of becoming symptomatic, not because of the infection from the appendix. It is also true that it may contain pancreatic tissue, even though gastric mucosa is much more common. Finally, although it is more frequently symptomatic in childhood than adulthood, being and remaining asymptomatic is the most likely scenario. For more information on this topic, please see the section on Meckel's Diverticulum.

3. Answer: C

There is no such thing as a “normal” postoperative fever, and a high level of suspicion for complications must always be maintained. There is no reason to believe that other abdominal pathologies will trigger an episode of Meckel diverticulitis. Her Meckel almost certainly remains an “innocent bystander.” Although a urinary tract infection is certainly possible, the characterization of pelvic pain rather than dysuria should increase suspicions of a pelvic abscess. This would ultimately need to be ruled out with an oral and IV contrast-enhanced CT scan. For more information on this topic, please see the section on Complications under the heading Acute Appendicitis.

4. Answer: A

Persistent vomiting typically leads to a hypokalemic, hypochloremic alkalosis because the kidney “wastes” hydrogen ions in the collecting ducts to preserve potassium and sodium ions. The dehydration will also typically lead to a prerenal azotemia. For more information on this topic, please see the section on Pathophysiology under the heading Small Bowel Obstruction and Chapter 2.

5. Answer: D

A classic supine and upright abdominal x-ray (AXR) is the easiest and quickest, and it may be the only study needed in the typical adhesive SBO. It is important to specify “supine and upright” or “flat and upright,” as a plain AXR order typically means a KUB (kidneys, ureters, bladder) taken in the supine position, which will not reveal air-fluid levels.

A CT scan gives more information, being able to image fluid as well as air-filled loops, and it allows assessment of the bowel wall. However, it subjects the patient to much more radiation, and rectal contrast is not indicated unless there is a suspicion of colorectal pathology.

MRI scans, which may give additional information about solid organs, typically give less information about intestines than a CT scan, although there is no radiation involved, which may be important in

pregnancy.

An upright chest x-ray might reveal distended loops of bowel but is typically ordered to look for free air under the diaphragm or fluid layering in the hemithoraces in other clinical situations.

Abdominal sonograms do not image bowel well and are particularly unrevealing when large amounts of gas are present.

For more information on this topic, please see the section on Radiographic Studies under the heading Small Bowel Obstruction.

Colon, Rectum, and Anus

Gregory J. Gallina, Imran Hassan, Jesse Moore, and Jacquelyn Seymour Turner

The colon, rectum, and anus are the terminal portion of the alimentary tract. Each has distinct anatomy and function and should be viewed as three separate entities. These organs are not biologically essential; one can live a virtually normal life without one's colon, rectum, and anus. Paradoxically, although the colon is much less vital for nutrition, fluid maintenance, and overall homeostasis than the small bowel, disease is far more common in the colon and rectum. The anus, anal canal, and anal sphincters play a critical role in continence, a function that is important for comfortable social interaction. Conditions of the colon and rectum such as diverticulosis coli, colon polyps, and adenocarcinoma of the colon and rectum and conditions of the anus such as hemorrhoids and anal fissures are frequent causes of office and emergency room visits. For these reasons, understanding colon, rectal, and anal anatomy, physiology, and pathology are important.

ANATOMY

Beginning at the ileocecal junction, the colon is approximately 150 cm in length. The cecum and proximal transverse colon develop from the midgut. The distal third of the transverse, descending, and sigmoid colon and the rectum are hindgut structures. The colon differs from the small bowel in five key ways: its caliber, its degree of fixation, the appendices epiploicae, the teniae coli, and the haustra. The diameter of the colon is variable. The cecum has an average diameter of 7.5 cm and the sigmoid colon has an average diameter of 2.5 cm. A considerable amount of the colon is retroperitoneal and fixed along the posterior abdominal sidewall. In addition, the colon has appendices epiploicae, small fat tags on the serosal surface. There are no appendices epiploicae on the cecum, appendix, or rectum. The entire colon has three distinct longitudinal bands known as teniae coli. These bands are the condensation of the longitudinal muscle fibers in the outer layer of the bowel wall. The teniae coli converge at the appendix and at the rectum, making these structures void of teniae. The colon also has haustra, outpouchings of bowel wall between the tenia coli. The bowel wall of the colon has the same layers as those of the small intestine: mucosa, submucosa muscularis, and serosa (Figure 15-1). The major histologic difference is that the colon has no villi (i.e., mucosal crypts of Lieberkühn from a more uniform surface with less absorptive area).

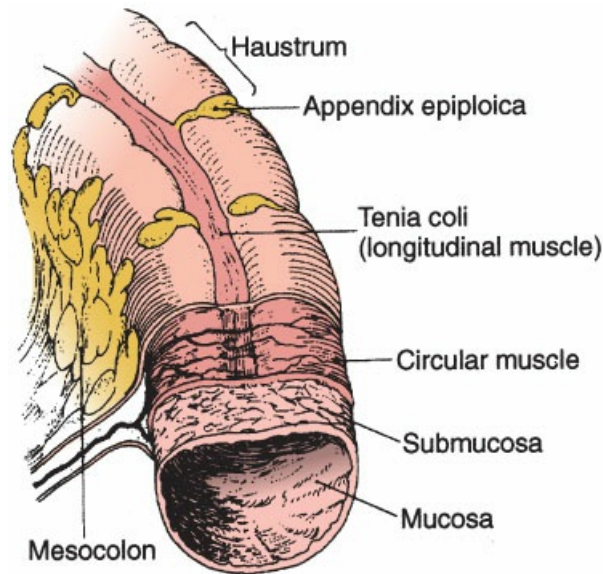

Figure 15-1 Oblique cross-section showing the layers of the colon wall. (Reprinted with permission from Hardy JD. Hardy's *Textbook of Surgery*. 2nd ed. Philadelphia, PA: Lippincott Williams & Wilkins; 1983.)

Colon

The cecum is a blind-ending pouch and the most proximal part of the colon, which lies in the right iliac fossa. There is no distinct division between the cecum and the ascending colon. The ascending colon extends from the ileocecal junction to the hepatic flexure, a fixed portion of the colon near the inferior surface of the right lobe of the liver. The ascending colon lies on the posterior abdominal wall and is covered by parietal peritoneum anteriorly, making it normally a fixed retroperitoneal structure. Distal to the hepatic flexure begins the transverse colon. The transverse colon is suspended between the hepatic and splenic flexure, another fixed portion of colon near the inferior surface of the spleen. The transverse colon is the most mobile portion of the colon. Attached to the antimesenteric transverse colon is the greater omentum. The descending colon is distal to the splenic flexure. Like the ascending colon, the descending colon lies on the posterior abdominal wall and is covered by parietal peritoneum anteriorly, making it a fixed retroperitoneal structure. Conversely, the sigmoid colon is an intraperitoneal structure distal to the descending colon. The sigmoid colon is known to be a redundant loop of colon in the left lower quadrant. It ends at the rectosigmoid junction, surgically known as a point where the teniae coli converge to form the rectum.

The blood supply to the colon is more complex than the blood supply to the small intestine. Like the small intestine, the ascending colon and proximal two-thirds of the transverse colon are supplied by the branches of the superior mesenteric arteries, whereas the distal third of the transverse colon, descending colon, and sigmoid colon are supplied by the branches of the inferior mesenteric artery. The importance of understanding this complex arterial blood supply is that in certain areas of the colon (e.g., the splenic flexure where there is a junction of two separate blood vessel systems), the blood supply may be relatively poor. The colon in this watershed area is at a high risk for ischemic complications.

Another unique aspect of the arterial blood supply to the colon is the marginal artery. This vessel runs parallel to and about 2 to 3 cm from the bowel wall. The marginal artery commences at branches of the right colic artery and ends with the sigmoidal contributories, thus connecting the colic branches of the superior

mesenteric artery and the inferior mesenteric artery (Figure 15-2). The venous drainage of the colon is less complex because most branches accompany the arteries and eventually drain into the portal system. The inferior mesenteric vein drains into the splenic vein, which joins the superior mesenteric vein to form the portal vein. Lymphatic drainage of the colon runs parallel the arterial blood supply. In general, there are several levels of lymph nodes between the pericolic lymph nodes and the periaortic plexus.

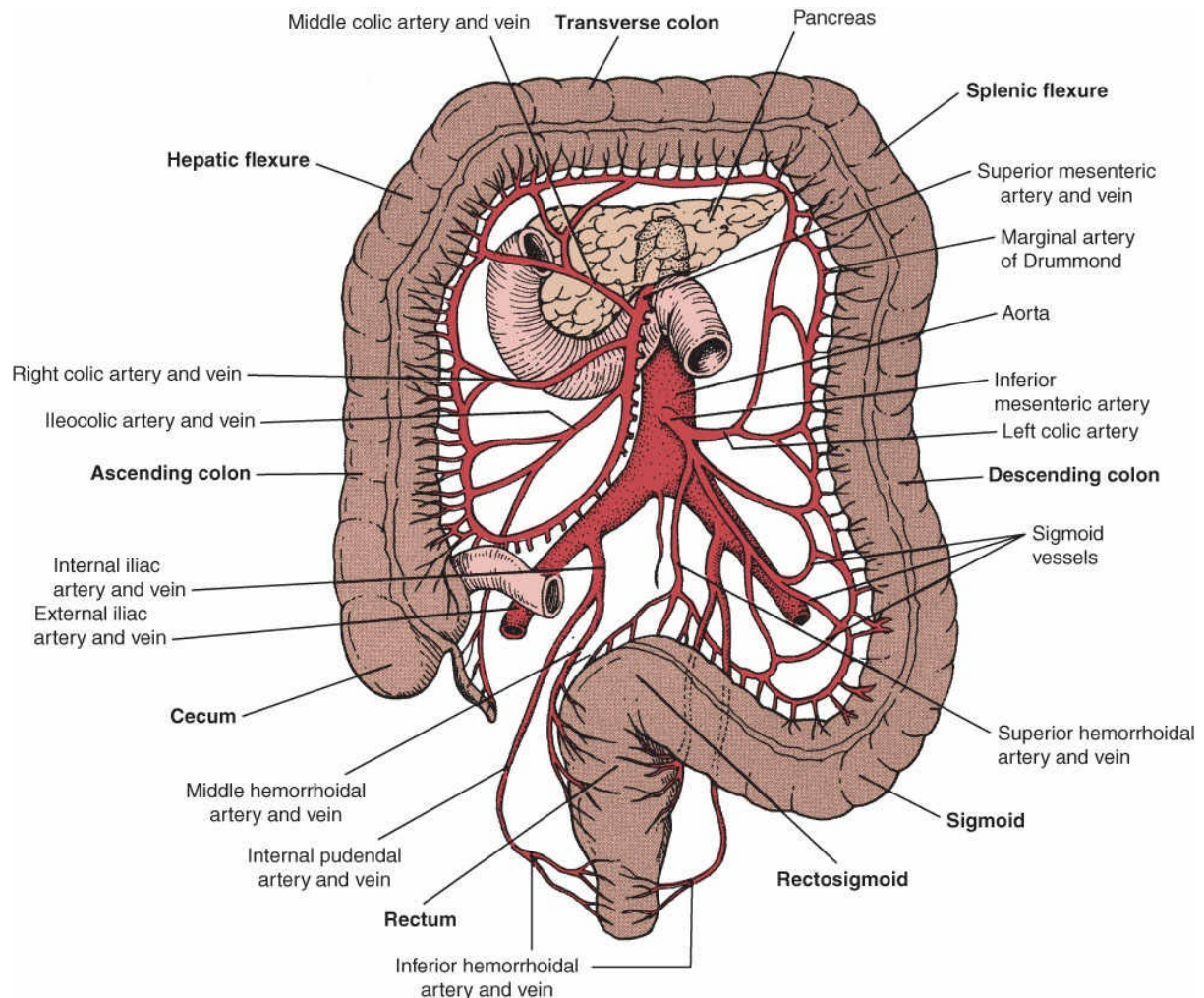

Figure 15-2 Normal anatomy and blood supply of the colon, rectum, and anus.

Innervation of the colon is primarily through the autonomic nervous system. Sympathetic nerves pass from the spinal cord through the sympathetic chains and ganglia to postganglia that end in Meissner's and Auerbach's plexuses in the bowel wall. Sympathetic stimulation causes inhibition of colonic muscular activity. Parasympathetic innervation comes from the vagus nerve for the colon proximal to the mid-transverse colon. The distal transverse colon and beyond is innervated by branches from the S2 to S4 nerve roots. Parasympathetic activity results in the stimulation of colon muscular activity. However, the most important control of colon activity appears to be mediated by regional reflex activity that occurs in the submucosal plexuses. Thus, patients with spinal cord transection continue to have relatively normal bowel function.

Rectum

The rectum begins at the rectosigmoid junction and ends at the anorectal ring, a muscular structure that is made up of the puborectalis sling. The rectum is about 12 to 18 cm in length. It includes three submuscular folds called the “rectal valves” (of Houston) (Figure 15-3). The upper two-thirds of the rectum is covered by peritoneum anteriorly and attached to the retroperitoneum posteriorly. The lower third of the rectum is completely extraperitoneal. Posteriorly, the rectum is separated from the sacrum at the level of S4 by an endopelvic fascia known as Waldeyer’s fascia. This fascia extends anteriorly to become Denonvilliers’ fascia, which separates the rectum from the prostate and seminal vesicles in men and the vagina in women. This fascia encompasses perirectal adipose tissue called the “mesorectum.” Mesorectum is a misnomer, as the rectum does not have true mesentery; however, the expression is still commonly used in surgical terminology. This fascia is important to identify as a plane of dissection for rectal cancer and clearing radial tumor margins. The rectum is supplied by the superior hemorrhoidal (also known as rectal) artery, which comes off the inferior mesenteric artery. The middle hemorrhoidal artery arises from the internal iliac to supply the distal rectum. The venous and lymphatic systems follow the arterial system as in the colonic blood supply. The superior hemorrhoidal vein and lymphatics drain into the inferior mesenteric vein and lymph nodes, respectively, which ultimately drains into the portal system. The middle hemorrhoidal vein and lymphatics drain into the internal iliac veins and lymph nodes, respectively, which ultimately drain into the systemic system. This difference in venous drainage is critical to remember when considering rectal tumors and possible metastatic disease. Sympathetic innervation of the upper rectum arises from L1, L2, and L3. After synapsing at the preaortic plexus, postganglionic fibers follow the inferior mesenteric artery and superior rectal artery. Sympathetic innervation of the lower third of the rectum is innervated by the presacral nerves, which form the hypogastric plexus and ultimately two hypogastric nerves. Parasympathetic innervation arises from S2, S3, and S4, which form the nervi erigentes.

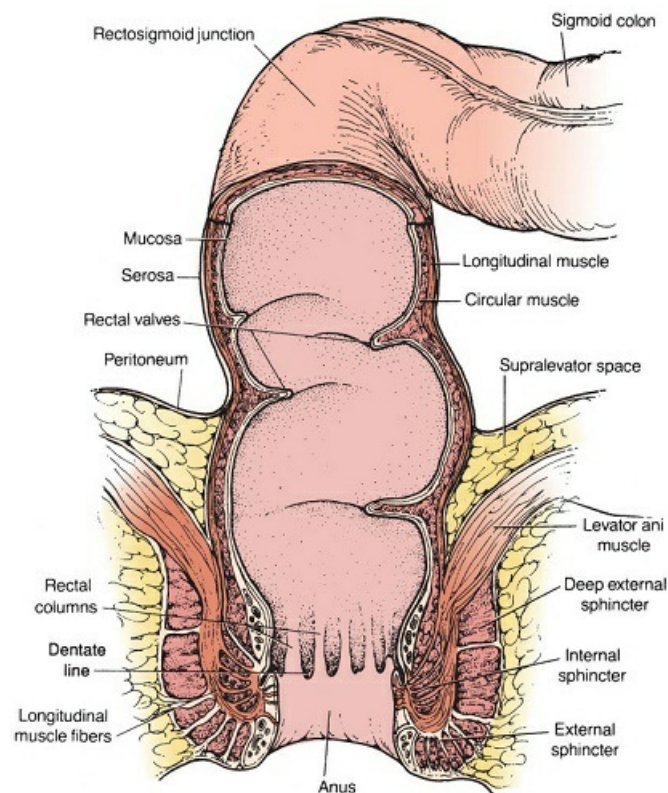

Figure 15-3 Normal anatomy of the rectum and anal canal.

Anus

The anus is the terminal portion of the alimentary tract. The anal sphincter complex is composed of an internal anal sphincter, which is an inner circular smooth muscle, and an external sphincter, which is an outer elliptical striated muscle. The internal sphincter is a continuation of the inner circular smooth muscle of the rectum and is involuntarily controlled. The external sphincter is a continuation of the levator ani muscle and has some voluntary control. The anal canal is 2.5 to 5 cm in length. This canal extends from the anorectal ring to the anal verge. The anal verge is the distal junction of the anal canal and the skin that bares hair follicles and glands. The anal verge is an important landmark used to localize pathology.

Within the anal canal lies the dentate line (see Figure 15-3). Immediately proximal to the dentate line are longitudinal folds called the “columns of Morgagni.” Anal crypts terminate at the base of these columns, where secretions are discharged. A variable number of glands (6 on average) empty into each crypt. Above the dentate, the anal mucosa is insensate. The anus above the dentate line is innervated by both the sympathetic and parasympathetic systems. The anus below the dentate line is innervated by the somatic nervous system, which makes that portion of the anal canal sensate.

Venous and lymphatic drainage also vary according to the dentate line. Above the dentate line lies the internal hemorrhoidal plexus or cushion, which drains into the middle and inferior hemorrhoidal vein. In addition, the lymphatics above the dentate line drain into the inferior mesenteric and internal iliac nodes. The external hemorrhoidal plexus and lymphatic drainage below the dentate line drain into the inferior hemorrhoidal vein and lymph nodes and ultimately to the superficial inguinal lymph nodes, respectively. The arterial supply to the anal canal and anal sphincters is supplied by the inferior hemorrhoidal artery which originates from the internal pudendal artery, a branch of the internal iliac (see Figure 15-2).

PHYSIOLOGY

The colon and rectum play some role in maintaining body homeostasis via three main functions: (1) they absorb water and electrolytes from liquid stool, (2) through fermentation, they help digest some starches and protein that are resistant to digestion and absorption by the small bowel, and (3) they serve as storage for feces. In addition, the rectum and anus are key components for defecation.

The small bowel delivers 1 to 2 L of chyme to the cecum every day. Up to 90% of the water contained in chyme is absorbed, leaving <200 mL of fluid evacuated daily in solid stool. Digested material spends a significant amount of time in the cecum and ascending colon, where there is mixing of the chyme and intestinal flora. The cecum and the ascending and transverse colon regulate most of the sodium and water absorption. Ninety percent of sodium in the ileal effluent is actively absorbed in exchange for secretion of potassium. Chloride absorption occurs by both passive (75%) processes, created by a favorable electrochemical gradient from sodium absorption, and active (25%) processes through an active chloride-bicarbonate antiport where bicarbonate is secreted in exchange.

The colon harbors a greater number and variety of bacteria than any other organ in the body. It is host to more than 400 types of bacteria, most of which are anaerobes; *Bacteroides fragilis* is the most common

anaerobic Gram-negative rod. The colonic flora is also abundant in Gram-positive organisms, such as enterococci and *Clostridium* species. Colonic bacteria perform a number of important functions for the host, including degradation of bile pigments and production of vitamin K. Colonic bacteria ferment undigested starches and proteins, producing short-chain fatty acids that are absorbed by the colon. Short-chain fatty acids are needed by colonic epithelium for metabolism, maintenance of low luminal pH, and increase of regional blood flow, and aid in the transport of sodium, bicarbonate, and water. Bacterial fermentation produces approximately 800 to 900 mL/d of colonic gas, which is mostly passed by flatus. The composition of gas is mostly nitrogen (70%) from swallowed air.

The digestive function of the colon represents only a small portion of the total digestion and absorption of nutrients that take place in the body. Therefore, surgical resection of the entire colon and rectum does not impact a person's capacity to maintain normal nutrition.

Colonic motility is unique among organs of the alimentary tract because of the multiple types of contraction patterns, including segmental and mass contractions. Slow waves are intermittent, low-frequency, segmental bidirectional contractions that aid in the mixing of fecal matter. Mass contractions produce strong, propulsive contractile movements that occur over a long length of the colon. They begin in the transverse colon and are useful for moving stool stored in the descending colon toward the rectum and anus. Mass contractions seem to occur after awakening and following the intake of food and are associated with the urge to defecate.

Defecation involves a complex interplay among the distal colon, rectum, and pelvic floor muscles, coordinating the relaxation and contraction of several muscle groups. Normal frequency of defecation can range from every 8 hours to every 72 hours, with an average of once a day. Frequency can be affected by type and volume of food and fluid intake, physical activity, medications, and levels of stress. Severe or new onset constipation (ability to pass flatus, but not stool) and obstipation (inability to pass stool or flatus) are examples of changes that should be evaluated.

The physiology of fecal continence is the result of complex interactions between sensory and involuntary and voluntary motor functions of the rectum, pelvic floor muscles, and anal sphincters. When stool distends the proximal rectum, the external anal sphincter contracts and the internal anal sphincter relaxes, allowing sampling of the rectal contents. If elimination is to proceed, there is voluntary inhibition of the external anal sphincter contractions. This very sensitive mechanism allows the passage of gas and stool to occur at an appropriate time. The inability to perform these functions and control the passage of gas and stool leads to incontinence.

EVALUATION

There are multiple modalities to evaluate the colon, rectum, and anus. The most important initial evaluation is still a complete history and a thorough abdominal and rectal exam. The abdominal exam should include all four key components: inspection, auscultation, percussion, and palpation. It is important to perform a digital rectal exam in patients with both anorectal and abdominal complaints. There is a tendency to defer the digital rectal exam because of patient embarrassment or physician inconvenience. However, deferring the rectal exam can result in missing a critical diagnosis and should not be forgone.

Endoscopy

Further investigation of the anal canal and rectum can be accomplished in the office using rigid and flexible endoscopes. An anoscope is a small rigid handheld scope that is available in several varieties to evaluate diseases in the anal canal and distal rectum. The rigid proctoscope is longer than the anoscope and is the best tool for evaluating rectal diseases and causes of rectal bleeding such as rectal polyps, cancer, and proctitis (Figure 15-4). If possible, the patient should be advised to take a small-volume enema to aid in visualization of the rectal mucosa prior to the office visit. Rigid proctoscopy can be used intraoperatively to assess a colorectal anastomosis.



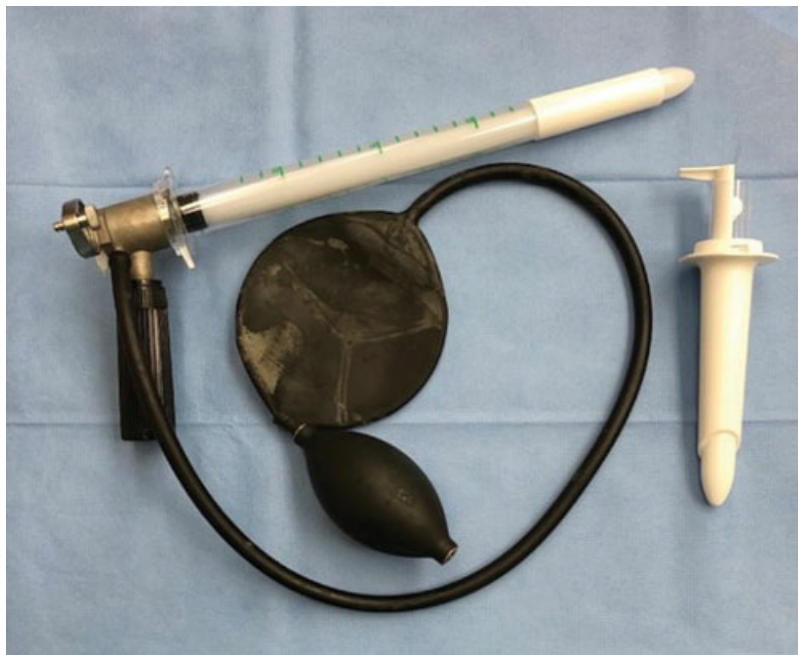

Figure 15-4 Disposable rigid proctoscope on the left and disposable anoscope on the right used to evaluate the rectum and anus, respectively. (Image courtesy of Jacquelyn Turner, MD.)

Some offices are equipped to perform flexible sigmoidoscopy. Otherwise, this exam is performed in an endoscopy suite or operating room. Patients should take an oral bowel preparation or an enema, if possible, prior to examination to aid in visualization. Flexible sigmoidoscopy allows for visualization of the last 30 to 65 cm of the colon and rectum. Sites of hemorrhage and obstruction in the rectum and sigmoid colon can be identified and excessive colonic gas can be evacuated. If polyps or neoplasms are found, the patient should get a full colonoscopy.

Because colonoscopy allows for visualization of the entire colon and rectum, and the last few centimeters of the terminal ileum, it is the most accurate diagnostic tool for pathology in the distal alimentary tract. In addition to being a diagnostic tool, colonoscopy can also be used for endoscopic intervention with the ability to remove polyps, decompress the colon, dilate strictures, control bleeding, biopsy tumors or inflammatory conditions, and remove foreign bodies. An oral bowel preparation is needed prior to the exam. Once pathology is found, colonoscopy is the primary diagnostic modality for follow-up surveillance at variable intervals.

Diagnostic Radiologic Exams

Plain films of the abdomen are a valuable initial radiologic test to obtain for the evaluation of anyone with abdominal pain. Specifically, an abdominal series includes an upright abdomen film to assess for air fluid levels and an upright chest or left lateral decubitus abdominal film to assess for free intraperitoneal air. This series of films is not only useful for evaluating pneumoperitoneum, it is also useful for evaluating the bowel gas patterns and detecting large-bowel obstruction.

A single-contrast barium enema can aid in diagnosing colonic strictures, diverticulosis, volvulus, and sites of colonic obstruction (Figure 15-5). Barium enemas can also be used to evaluate the patency of rectal stumps after colostomy procedures. Moreover, contrast enemas using gastrografin can also be helpful in evaluating a colorectal anastomosis, especially if a leak is suspected.



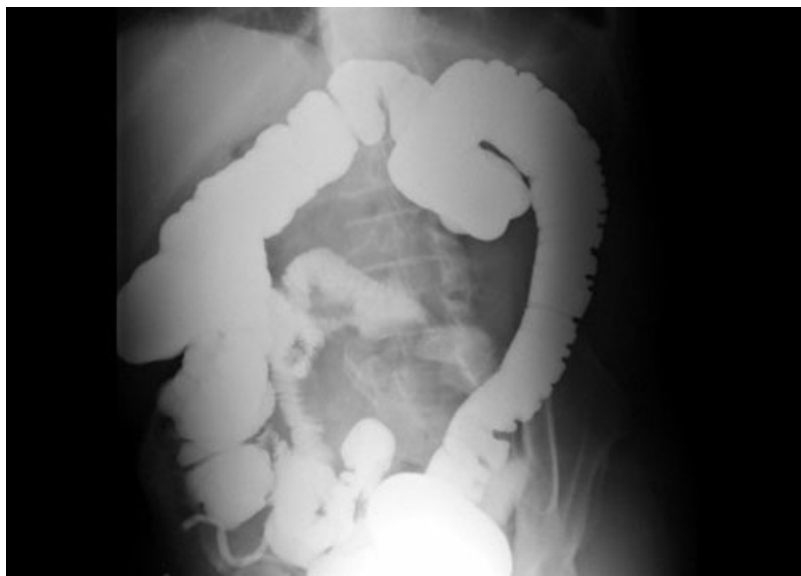

Figure 15-5 Single-contrast barium enema. (Image courtesy Jacquelyn Turner, MD.)

Computed tomography (CT) scans of the abdomen and pelvis are useful in diagnosing and managing a wide variety of abdominal diseases. For example, the diagnosis of diverticulitis is best confirmed with an abdominal CT scan. Other uses include evaluation for metastatic cancer in patients diagnosed with colon and rectal cancer, assessing the severity of colitides, determining the site of bowel obstruction, and distinguishing between a complete and partial bowel obstruction. CT scans of the abdomen and pelvis are often performed with intravenous (IV) and oral contrast. Rectal contrast is occasionally given to help opacify the lumen of the rectum and distal colon. Positron emission tomography is best used to determine recurrent and metastatic cancer.

More detailed evaluation of the rectum and anus can be accomplished with a magnetic resonance imaging (MRI) or anorectal ultrasound. These exams are useful for the assessment of complex perirectal/anal abscesses and fistulae and determining the integrity of anal sphincters. When staging for cancer, MRI and rectal ultrasound are used to determine the depth of tumor invasion and to assess for enlarged perirectal and perianal lymph nodes. MRI is also useful for assessing the resectability of rectal tumors.

Lower gastrointestinal (GI) bleeding can be assessed with technetium-labeled red blood cell scanning and

angiography (Figure 15-6). Technetium-labeled red blood cell scanning is indicated when bleeding is less rapid and the patient is stable. This nuclear medicine test can detect bleeding when the bleeding rate is <0.1 mL/min, but a positive scan does not localize the bleeding. A positive scan is most often followed by mesenteric angiography in an attempt to localize the bleeding site. Angiography is useful in detecting the source of moderate or rapid colonic bleeding (rate >0.5 mL/min). It is not helpful in patients with slow, chronic blood loss. Angiography is not only diagnostic but also therapeutic through endovascular interventions to occlude the offending vessel.

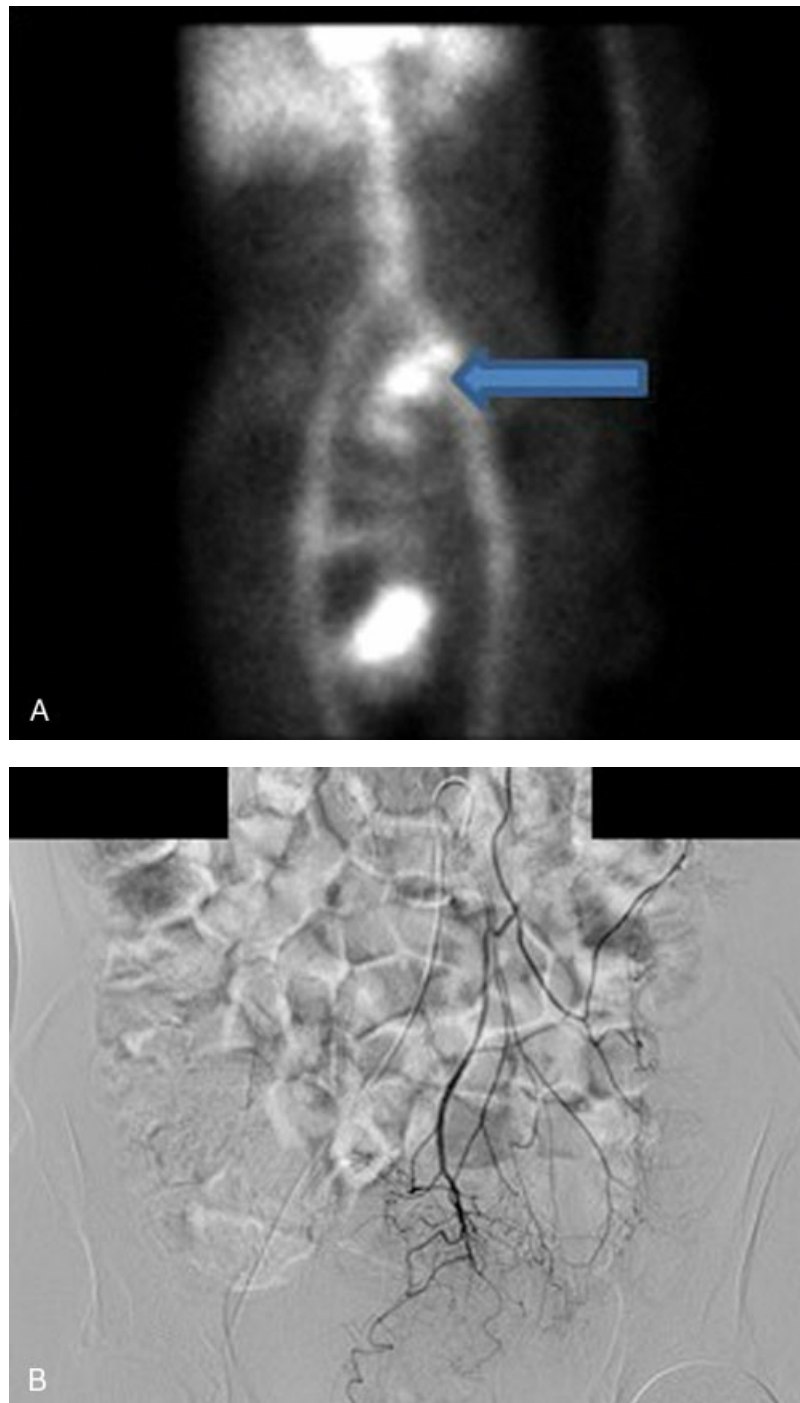

Figure 15-6 A, Technetium scan with activity in left lower quadrant (LLQ) (*arrow*). B, Normal inferior

mesenteric arteriogram in the same patient. (Both images courtesy Jacquelyn Turner, MD.)

TERMINOLOGY

Understanding the treatment of colonic diseases requires familiarity with terms that are unique to this organ. Colostomy, for example, is the surgical procedure in which the colon is divided and the proximal end is brought through a surgically created defect in the abdominal wall (Figure 15-7). The distal end of the bowel is either closed and placed in the peritoneal cavity as a blind limb (Hartmann's procedure) or brought out inferiorly to the colostomy through the abdominal wall as a mucous fistula. A loop colostomy is created by bringing a loop of colon through a defect in the abdominal wall, placing a rod underneath, and making a small hole in the loop to allow stool to exit into a colostomy bag. An ileostomy is a similar procedure in which ileum is brought through the abdominal wall to divert its contents from distal disease or, in proctocolectomy, to serve as a permanent stoma.

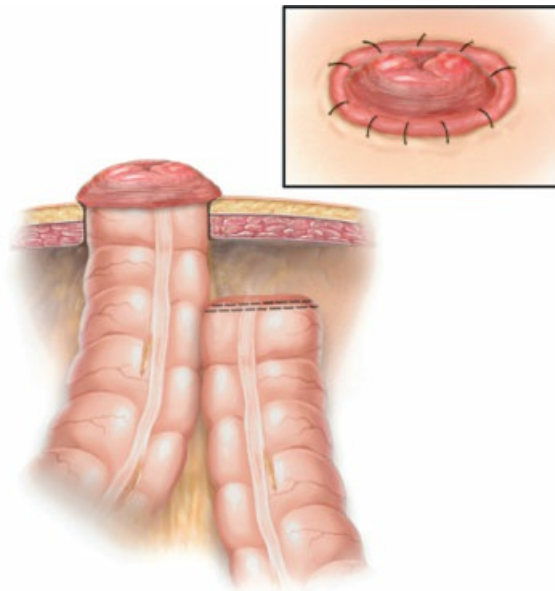

Figure 15-7 Lateral and anterior appearance of an end colostomy. (Reprinted with permission from Mulholland MW. *Operative Techniques in Surgery*. 1st ed. Philadelphia, PA: Wolters Kluwer Health; 2015.)

Stomas can be temporary or permanent. Whether an ileostomy or colostomy, stomas are usually performed when stool needs to be diverted for one of the following reasons: (1) a distal anastomosis needs to heal before bowel continuity is restored; (2) the ends of the bowel are not suitable for an immediate anastomosis after resection (e.g., severely inflamed bowel, questionable vascular supply); (3) the conditions are not right for proceeding (e.g., severe fecal peritonitis, patient too unstable or too sick to tolerate the procedure); and (4) there is not enough bowel left for reanastomosis (abdominoperineal resection [APR]).

Other terms that often confuse medical students include proctocolectomy, APR, and low anterior resection (LAR). *Procto* is the Greek word for the Latin word *rectum*. Proctocolectomy is operative removal of the entire colon and rectum (e.g., for ulcerative colitis or polyposis syndromes). APR, which is used in the surgical treatment of very low rectal cancers, is the operative removal of the lower sigmoid colon and the entire rectum and anus, leaving a permanent proximal sigmoid colostomy. LAR, which is used to surgically treat

cancers in the middle and upper sections of the rectum, is removal of the distal sigmoid colon and approximately one-half of the rectum, with primary anastomosis of the proximal sigmoid to the distal rectum.

BENIGN COLONIC DISORDERS

Diverticulosis

Diverticulosis of the colon is the most common anatomic abnormality of the colon seen during colonoscopy. For years, it was considered to be a disease that affected the Westernized world; however, recent data have suggested an increase in its prevalence throughout the world. The prevalence of colonic diverticulosis increases with age. In the United States, one-third of the adults under the age of 50 have diverticulosis and over two-thirds of the population over the age of 80 has colonic diverticula on colonoscopy. The majority (80%) of patients remain asymptomatic during their lifetime.

Factors associated with the development of diverticulosis include age and diet, but whether it is related to general relaxation of the colonic tissue or to lifelong dietary habits is not clear. Dietary influences have been implicated on the basis of comparative geographic epidemiology; these studies implicate the lower-fiber diet found in Western Europe and the United States.

Most of the colonic diverticula are located in the sigmoid colon, but they can also be present on the right side or throughout the entire colon as pan diverticulosis. There are two types of diverticula found in the colon. Congenital or “true” diverticula have herniation of all three of the colonic wall layers and are usually present on the right side of the colon. Although these are infrequent among Western populations, they are common in Asians. Acquired or “false” diverticula are characterized by herniation of the colonic mucosa and submucosa through defects in the muscular layer at the weakest point in the colonic wall, which are the sites of penetration of blood vessels into the colon wall. It has been postulated that lower stool bulk results in slow transit times and the need for higher luminal pressures for propulsion, with the resultant increased force causing herniation of the mucosa and submucosa at the site of the vascular penetration of the bowel wall (Figure 15-8).

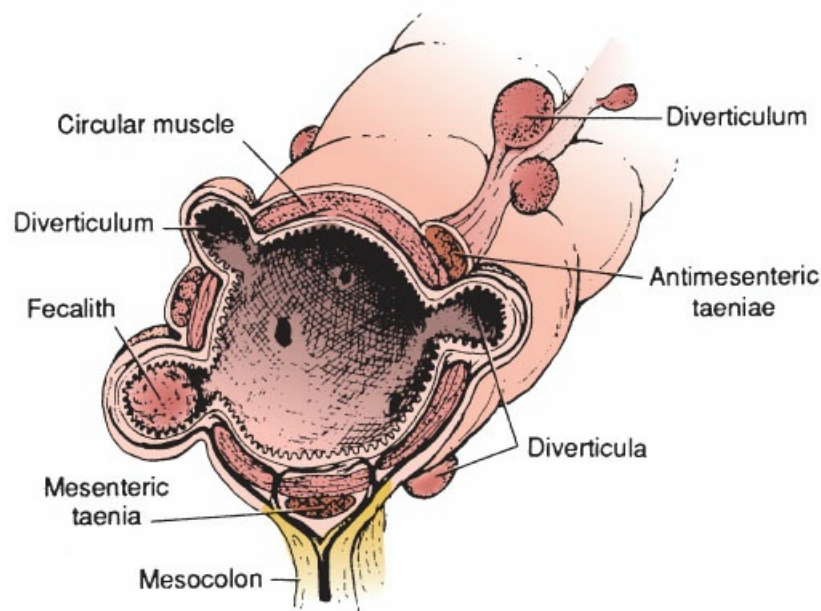

Figure 15-8 Mucosal herniation characteristic of diverticulosis. Most herniations occur at a site where the blood vessel penetrates the bowel wall.

The term *diverticular disease* implies that the diverticula result in an illness, and it is defined as clinically significant and symptomatic diverticulosis. The symptoms can be due to diverticulitis, in which there is macroscopic evidence of inflammation, or from other less well-understood manifestations, in which there is no evidence of overt inflammation but patients complain of various abdominal symptoms. This condition has now been defined as symptomatic uncomplicated diverticular disease (SUDD) (Figure 15-9). Symptoms of SUDD are thought to be in part due to visceral hypersensitivity in the absence of identifiable colonic inflammation. It is characterized by recurrent abdominal pain, often localized to the left lower quadrant, and functional changes in bowel habits, including bleeding, constipation, diarrhea, or alternating constipation and diarrhea. The physical examination is most often unremarkable, or it shows mild tenderness in the left lower quadrant. By definition, fever and leukocytosis are absent. Additional radiologic findings may include segmental spasm and luminal narrowing. Endoscopic evaluation of the colon generally does not show any mucosal abnormalities other than diverticulosis. The treatment of SUDD is adherence to a high-fiber diet or fiber supplementation.



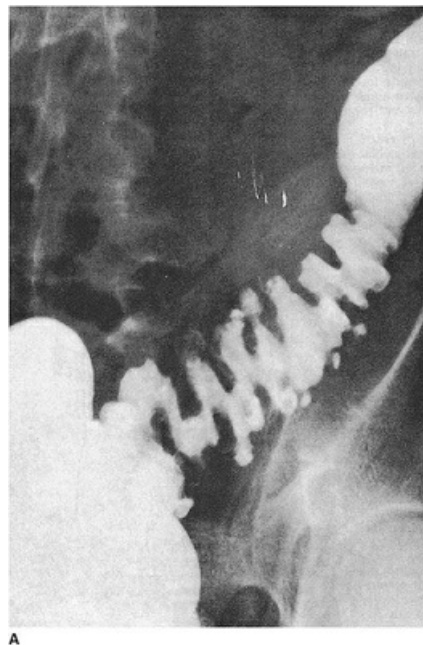

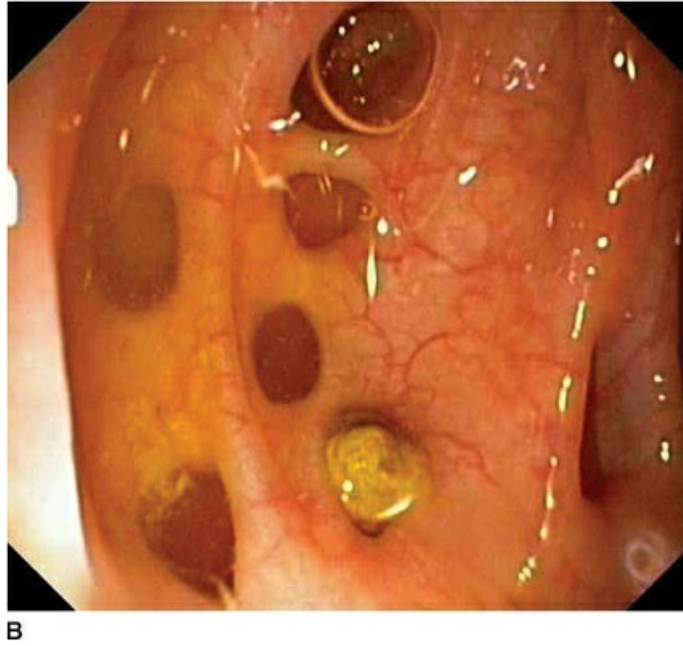

Figure 15-9 A, Sigmoid diverticulosis shown on barium enema. B, Diverticular openings seen during routine colonoscopy.

Diverticulitis

Diverticulitis is an infection of one or more diverticula, including extension into adjacent tissue. The condition is initiated by obstruction of the neck of the diverticulum by a fecalith. The obstruction leads to microperforation that results in inflammation in the colon wall or macroperforation that involves the pericolic tissues. Acute diverticulitis presents along a spectrum of severity that can be broadly categorized as uncomplicated diverticulitis and complicated diverticulitis. Uncomplicated diverticulitis is characterized by left lower quadrant abdominal pain (subacute onset), fever, alteration in bowel habits (constipation or diarrhea), and occasionally a palpable mass.

Clinical Presentation of Diverticulitis

The clinical presentation of complicated diverticulitis is a function of the consequences of the diverticular perforation, including abscess formation, fistula development, free perforation, and partial or total large-bowel obstruction. Patients with an abscess will usually have symptoms similar to but more exaggerated than those of patients with uncomplicated diverticulitis, including left lower quadrant pain, fever, tenderness, and leukocytosis (Figure 15-10).



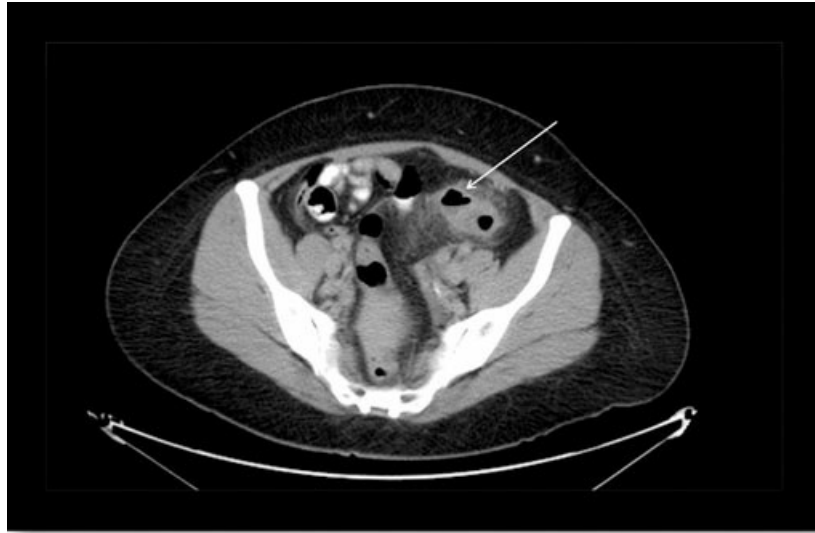

Figure 15-10 Computed tomography scan demonstrating abscess caused by diverticular perforation.

Colovesical fistula is the most common type of fistula caused by diverticulitis. It is more common in men than in women who have not had a hysterectomy, because the uterus acts as an anatomic barrier between the colon and the urinary bladder and vagina. However, women who have undergone a hysterectomy can develop a colovesical or colovaginal fistula. Fistula formation may be associated with diarrhea, stool per vagina (colovaginal fistula), pneumaturia and recurrent urinary tract infections (colovesical fistula), or skin erythema with a furuncle rupturing and associated stool drainage (colocutaneous fistula). The diagnostic workup includes a CT scan and colonoscopy to rule out other mucosal abnormalities. The finding of air in the urinary bladder in the absence of recent bladder instrumentation supports the diagnosis of colovesical fistula. Cystoscopy is sometimes indicated to rule primary bladder pathology. In the majority of cases, a definite fistulous communication is not identified and the diagnosis is based on clinical suspicion.

Patients with free perforation present with diffuse peritonitis and large amounts of free air or fluid on imaging studies. They may exhibit signs of septic shock and hemodynamic instability. Colonic obstruction from a diverticular stricture is usually an insidious process that may cause few symptoms until the degree of obstruction has become quite advanced. The patient will have symptoms of a large-bowel obstruction including abdominal distension and high-pitched bowel sounds.

Treatment of Diverticulitis

Treatment of the complications of diverticular disease is directed at the specific complication (Table 15-1). The treatment of acute diverticulitis is initially medical in 85% of cases. Although a proportion of patients can be managed as outpatients, patients with severe pain require hospital admission with IV hydration, giving the patient nothing by mouth (NPO), and administering IV antibiotics (usually broad coverage of Gram-negative coliforms as well as coverage for anaerobes, particularly *B. fragilis*) for 5 to 7 days. Most patients respond to nonoperative treatment and do not require further therapy. However, a subsegment of this group has repeated bouts of acute diverticulitis, requiring subsequent hospitalization. In all cases of treated diverticulitis, a follow-up colonoscopic examination is necessary to rule any other mucosal abnormality such as malignancy or colitis.

TABLE 15-1 Indications for Surgery in Diverticular Disease

Free perforation
Obstruction
Intractability
Bleeding
Fistula

For several decades, it was believed that any patient who has had two severe bouts of diverticulitis requiring hospitalization should undergo elective sigmoid colectomy (the site of the problem in 95% of cases). However, studies of the natural history of diverticulitis in large groups of patients have shown that although some patients have subsequent episodes of diverticulitis, it is the initial episode that is the most severe. Considering the costs and complications associated with resection of the sigmoid colon, this has prompted a shift in how many patients with diverticulitis are approached. At present, most surgeons manage patients with uncomplicated diverticulitis on a case-by-case basis. A person who has one episode of diverticulitis every 3 years is most likely to be managed nonsurgically as described previously. However, a patient who has episodes of uncomplicated diverticulitis requiring hospitalization several times a year is more likely to be advised to consider elective sigmoid colon resection after a detailed discussion of the associated risk and expected benefits.

Small abscesses adjacent to the colon or within the colonic mesentery may respond to bowel rest and IV antibiotics. Larger abscesses (>5 cm) are treated with percutaneous drainage by interventional radiology, along with bowel rest and IV antibiotics. These patients are encouraged to consider sigmoid resection with primary anastomosis after abscess resolution, because it is generally felt that up to 40% of patients will suffer recurrent abscess formation without surgery.

The primary treatment for fistulae from diverticular disease is surgery. For colovesical fistula, primary closure of the bladder and resection of the sigmoid colon with primary anastomosis are the usual forms of treatment. Similarly, colovaginal fistula is treated with fistula division with sigmoid colon resection and reanastomosis; the opening in the vagina is most often allowed to close by secondary intention. Most colovesical and colovaginal fistula surgery is done electively, because patients are rarely ill from these fistulas.

Patients who present with free perforation or large-bowel obstruction are typically operated on emergently. The most common procedure is the Hartmann's procedure. The diseased sigmoid colon is resected and an end colostomy is created. The rectum is left in place for possible colostomy closure and reestablishment of intestinal continuity at a later date (Figure 15-11).

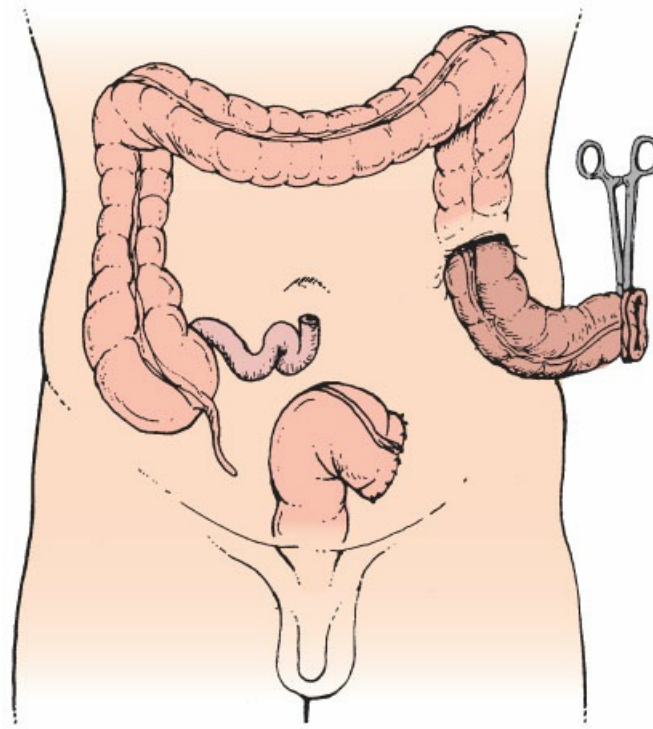

Figure 15-11 Operative therapy for diverticular disease usually involves resection of the sigmoid portion of the colon. If the operation is done for acute perforation or obstruction, the segment may be resected, a diverting colostomy brought to the abdominal wall, and the distal rectal stump oversewn (Hartmann's procedure). A second stage of the operation involves colostomy takedown and anastomosis to the rectal stump.

Diverticular Bleeding

Lower GI bleeding is defined as bleeding that comes from a source distal to the ligament of Treitz. Approximately 70% of lower GI bleeds are caused by diverticulosis, with bleeding as the primary presenting symptom in 5% to 10% of all patients with diverticular disease. Massive bleeding is defined as being sufficient to warrant transfusion of more than four units of blood in 24 hours to maintain normal hemodynamics. In one-fourth of diverticular bleeds, the bleeding is massive and can be fatal if not diagnosed and appropriately treated.

Clinical Presentation and Evaluation of Diverticular Bleeding

Patients with diverticular bleeding present with painless, profuse, bright, or dark red rectal bleeding. The volume of blood will determine whether the patient exhibits signs and symptoms of hemodynamic instability and shock, including hypotension and tachycardia. Several other colonic pathologies can present with similar symptoms, including angiodysplasia, malignancy, ischemic colitis, and inflammatory bowel disease (IBD).

After the history, physical examination, and resuscitation with volume expanders and blood transfusions, the diagnostic approach to the patient with lower GI bleeding includes insertion of a nasogastric tube with aspiration until bile is seen (to rule out an upper GI source) and rectal examination including proctoscopy to rule out severe hemorrhoidal bleeding or any other anorectal pathology. If patients are taking anticoagulating medications or are on antiplatelet agents, these medications should be held or reversed, if possible.

There are several diagnostic algorithms to evaluate a lower GI bleed, the most common of which includes performing a colonoscopy, because it is diagnostic and can be therapeutic. Before a colonoscopy can be performed, a mechanical bowel prep using lavage should be completed to clear the colon of stool and old blood.

If bleeding continues or cannot be controlled by colonoscopy, angiography is the next diagnostic procedure of choice. Mesenteric angiography is useful in detecting the source of moderate or rapid colonic bleeding, defined as a bleeding rate of 0.5 mL/min or more. Identification of the bleeding site allows for segmental resection of the colon, if needed. In another diagnostic approach, a nuclear scan can be used as the first diagnostic test because it may be more sensitive than colonoscopy and angiography.

Treatment of Diverticular Bleeding

Most diverticular bleeding will stop with supportive measures, including fluid resuscitation and reversal of anticoagulation, without invasive interventions. Invasive diagnostics and therapeutic interventions are indicated with ongoing bleeding and requirements for blood transfusion or hemodynamic instability despite adequate resuscitation.

When active bleeding is visualized from a diverticulum during colonoscopy, it can be controlled with clips, cauterization with the application of energy, or coagulation with injection of epinephrine. If on colonoscopy the bleeding site cannot be identified or controlled, mesenteric angiography can be used therapeutically. Vasopressin can be instilled through the angiography catheter just at the bleeding site, successfully stopping bleeding in over 80% of cases. However, because >50% will rebleed, vasopressin instillation is used as a temporizing measure, allowing patients to be resuscitated and then taken for colon resection when more stable, usually within 8 to 12 hours. Similarly, transcatheter embolization with tiny coils can be done to stop bleeding acutely, but is associated with a 6% to 22% risk of ischemia and infarction of the involved bowel segment. For this reason, coil embolization is most often used to temporize, as described earlier, with surgical resection of the involved bowel segment after the patient is resuscitated and stabilized. If the bleeding does not cease spontaneously, surgical resection of the involved segment of colon is indicated.

IBD: ULCERATIVE COLITIS AND CROHN'S DISEASE OF THE COLON

Chronic ulcerative colitis (CUC) and Crohn's disease (CD) are the two most common forms of IBD. CUC and CD have many overlapping as well as distinguishing characteristics in their pathophysiology and management. Both diseases occur as a result of a combination of genetic and environmental factors that cause an immune-mediated dysregulation within the mucosa, resulting in acute and chronic inflammation.

CUC involves the mucosa and submucosa and affects only the colon and rectum. CD is a transmural disease that can involve any part of the alimentary canal from the mouth to the anus. Approximately half the cases of CD involve the small and large bowel, usually at the ileocolic junction. Another 25% involve only the small bowel or large bowel. In about 10% of cases there is only perianal disease, but most patients will also have proximal involvement of the small and large bowel. Stomach and duodenal involvement is uncommon, occurring in about 2% of cases. The age of presentation for CUC and CD is bimodal, with almost two-thirds of cases presenting in the second and third decade and one-third of cases occurring around the fifth decade of life.

Gross differences that may be used to distinguish CD from ulcerative colitis include rectal sparing, skip lesions (in which diseased segments alternate with normal segments), aphthous sores, and linear ulcers. CD is discussed in greater detail elsewhere. This section focuses on ulcerative colitis.

The exact etiology of ulcerative colitis is unknown. Infections, immunologic, genetic, and environmental factors are implicated, but none is proven. The female-to-male ratio for CUC is 5:4. The disease is slightly more common in Western countries, and its annual incidence is 10 per 100,000 population. A family history of ulcerative colitis is present in 20% of patients. There is an increased incidence of the disease among certain Jewish ethnicities, but it is uncommon among African Americans and Native Americans.

Pathologic findings include involvement of the rectum (>90%) with variable proximal extension because the disease may involve the rectum (ulcerative proctitis), the left side of the colon (proctosigmoiditis or left-sided colitis), or the entire colon (pancolitis). The mucosa is initially involved, with lymphocyte and leukocyte infiltration that progresses to involve the submucosa with microabscess formation. The crypts of Lieberkühn are commonly affected (crypt abscesses), but muscle layers are rarely involved. These abscesses coalesce and erode the mucosa, leading to the formation of pseudopolyps which are readily identified on endoscopic examination.

In addition to the material contained here, the student should refer to Chapter 14, "Small Intestine and Appendix," for a further discussion CD.

Clinical Presentation and Evaluation of Ulcerative Colitis

The initial clinical presentation of ulcerative colitis is variable depending on the extent of involvement of the colon and disease severity. The disease may have a sudden onset, with a fulminant, life-threatening course, or it may be mild and insidious. Most patients usually present with bloody, mucopurulent diarrhea, accompanied by cramping, abdominal pain, tenesmus, and urgency. To varying degrees, patients have weight loss, dehydration, pain, and fever. The presentation of fulminant colitis or toxic megacolon is often associated with massive colonic dilation secondary to the destruction of the myenteric plexus. Patients may have severe constitutional symptoms related to sepsis, malnutrition, anemia, acid-base disturbances, and electrolyte abnormalities. Fever can be indicative of multiple microabscesses or endotoxemia secondary to bacteremia from translocation across the inflamed colonic mucosa.

Extraintestinal manifestations, including ankylosing spondylitis, peripheral arthritis, uveitis, pyoderma gangrenosum, sclerosing cholangitis, pericholangitis, and pericarditis, occur in a small percentage of patients. Physical exam findings will depend on the acuity and severity of the disease process at the time of examination. If the patient is seen in a quiescent phase, there may be few or no findings; if the patient is seen in an acute phase, there may be findings of an acute abdomen with distension, tympany, tenderness, and guarding.

The mainstay of diagnosis is endoscopy with biopsy. Typical endoscopic findings include friable, reddish mucosa with no normal intervening areas, mucosal exudates, and pseudopolypoidosis (Figure 15-12). A secondary diagnostic study can be a barium enema, in which mucosal irregularity may be seen, but this is now infrequently performed in clinical practice. No specific laboratory tests are diagnostic for ulcerative colitis; however, leukocytosis and anemia may be present. Serologic markers, such as perinuclear antineutrophil cytoplasmic antibodies, a group of IgG antibodies commonly elevated in autoimmune disease, may

corroborate the diagnosis.

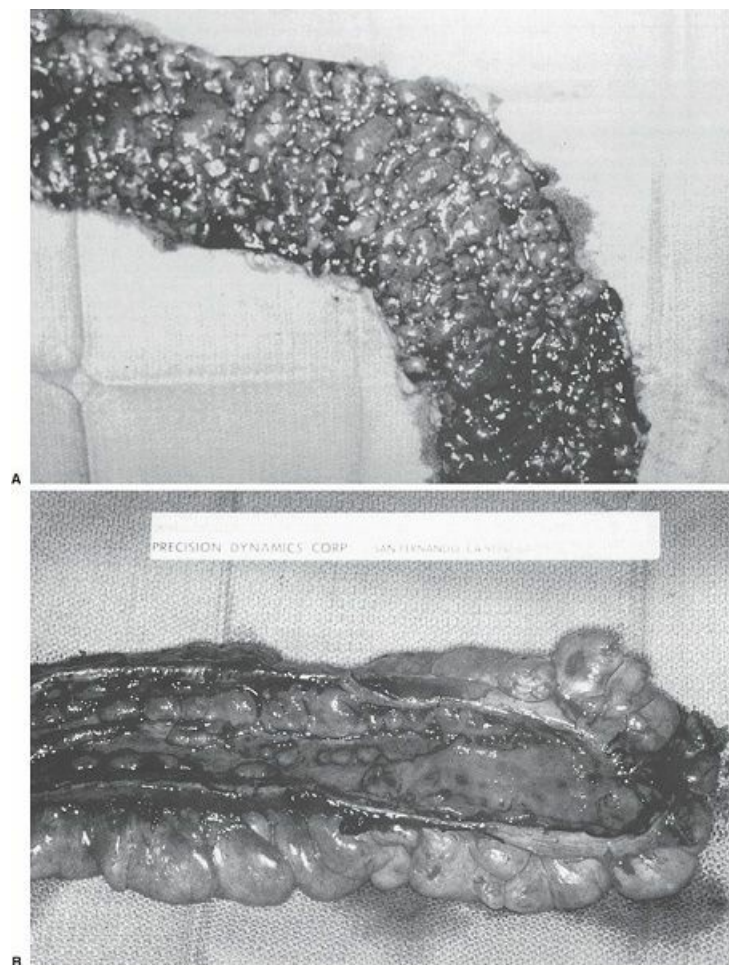

Figure 15-12 A, Severe ulcerative colitis showing pseudopolyps, deep ulceration, and friability. B, Severe Crohn's colitis showing linear ulcers and "cobblestoning."

The differential diagnosis includes other inflammatory or infectious disorders, including CD, infectious colitis, and pseudomembranous colitis. The disease that is most commonly confused with ulcerative colitis is CD of the colon. In approximately 10% of cases, there is an overlap of features; this type of colitis is called "indeterminate colitis." Its clinical behavior appears to be more like ulcerative colitis than CD. Table 15-2 shows distinguishing characteristics of both disease processes.

TABLE 15-2 Comparison of Ulcerative Colitis and Crohn's Colitis

	Ulcerative Colitis	Crohn's Colitis
Symptoms and Signs		
Diarrhea	Severe, bloody	Less severe, bleeding infrequent
Perianal fistulas	Rare	Common
Strictures or obstruction	Uncommon	Common
Perforation	Free, uncommon	Localized, common

Pattern of Development

Rectum	Virtually always involved	Often normal
Terminal ileum	Normal	Diseased in majority of patients
Distribution	Continuous	Segmented, skip lesions
Megacolon	Frequent	Less common

Appearance

Gross	Friable, bleeding granular exudates, pseudopolyps, isolated ulcers	Linear ulcers, transverse fissures, cobblestoning, thickening, strictures
Microscopic	Inflamed submucosa and mucosa, crypt abscesses; fibrosis uncommon	Transmural inflammation, granulomas, fibrosis
Radiologic	Lead-pipe, foreshortening, continuous, concentric	String sign in small bowel; segmental, asymmetric internal fistulae

Course

Natural history	Exacerbations, remissions, dramatic flare-ups	Exacerbations, remissions, chronic, indolent
Medical treatment	Initial response high (>80%)	Response less predictable
Surgical treatment	Curative	Palliative
Recurrence	No	Common

Treatment of Ulcerative Colitis

The current medical therapies for CUC can be divided into the following categories:

1. Corticosteroids, including systemic (methylprednisolone, prednisone), oral (budesonide), and topical (hydrocortisone enemas) preparations
2. 5-Aminosalicylates, including mesalamine (oral, enemas) and sulfasalazine (which is a mesalamine prodrug)
3. Immunomodulators, including thiopurines (6-mercaptopurine, azathioprine), methotrexate, cyclosporine
4. Antibiotics, including ciprofloxacin and metronidazole
5. Biologics, including antitumor necrosis factors agents like infliximab, adalimumab, and certolizumab pegol

The goal of treatment is to induce remission and then maintain remission of the active disease while minimizing side effects from therapy. There are two main management strategies that are commonly used: (1) accelerated step-up approach in which advanced therapies such as biologics are introduced rapidly or (2) aggressive top-down treatment approaches in which advanced therapies are started and then tapered. Management of CUC patients requires a multidisciplinary approach involving gastroenterologists, surgeons, nutritionists, pharmacists, nursing staff, and other members of the treatment team.

Surgical management is indicated for fulminant colitis, toxic megacolon, medically refractory disease, or

the development of dysplasia or cancer. Patients with fulminant colitis and/or toxic megacolon are at risk of perforation, massive bleeding, and life-threatening sepsis. Therefore, these patients require aggressive inpatient medical care, including gastric decompression, broad-spectrum antibiotics, IV administration of fluids, and nutritional support with hyperalimentation. The goal of this aggressive treatment is to convert these patients to a more stable condition, so that they can tolerate an operative intervention that can be associated with significant morbidity and even mortality.

Despite optimal medical therapy, 10% to 20% of patients will not respond to medical therapy over time or will develop significant side effects. The risk of developing cancer with CUC is dependent on the extent and duration of the disease. In patients with pancolitis, the risk increases 1% to 2% per year after the initial 10 years of disease.

In the past, the definitive operative procedure for ulcerative colitis was total proctocolectomy with permanent ileostomy. Subsequently, procedures were developed to maintain fecal continence, including the Kock's continent ileostomy, which involves constructing a reservoir with a continence-producing nipple valve out of the small intestine. However, because of the high incidence of the valve malfunctioning, this procedure is not commonly performed. Subtotal colectomy with ileoproctostomy was attempted in some patients who have less severe rectal involvement; unfortunately, this operation does not cure the disease and subjects the patient to the risks of recurrent disease or the development of a malignancy in the remaining rectum.

Proctocolectomy with ileoanal pouch anastomosis (Figure 15-13) is now considered the standard operative procedure. This involves removing the colon and rectum and constructing an ileal pouch from the small bowel that is connected to the anus, thereby sparing the patient a permanent ileostomy. This procedure can be performed as a one-stage procedure in which the colon and rectum are removed and a pouch is constructed without an ileostomy, as a two-stage procedure in which a pouch is constructed along with a diverting ileostomy that is later reversed (the second stage), or as a three-stage procedure in which the colon is removed and an end ileostomy is constructed (first stage), followed by construction of the pouch with a diverting ileostomy (second stage), and then followed by ileostomy reversal (third stage).

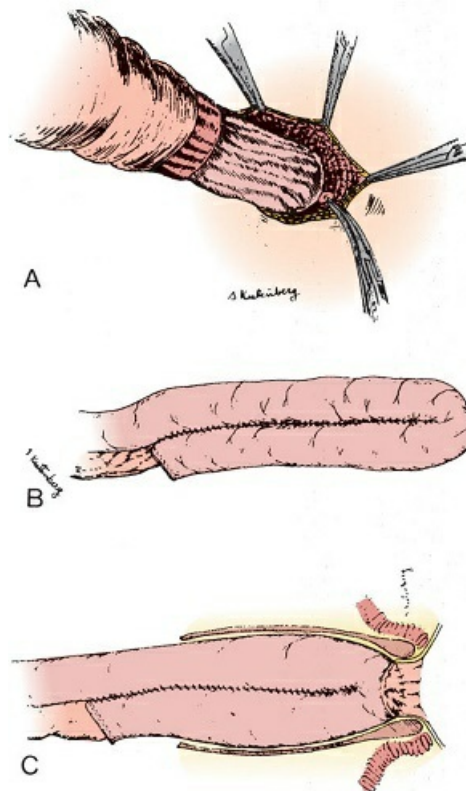

Figure 15-13 Ileoanal pouch anastomosis is the operation of choice for definitive treatment of ulcerative colitis and familial polyposis syndrome. **A**, The entire colon and rectum are removed. **B**, A small reservoir is constructed from the terminal ileum using a J-shaped configuration. **C**, This J-shaped pouch is then pulled through the muscular cuff and anastomosed to the dentate line to create a neorectum.

LARGE-BOWEL OBSTRUCTION

Colonic obstruction is a serious condition that requires early identification and appropriate diagnosis. It is important to distinguish true mechanical obstruction from pseudo-obstruction and ileus, because treatment vastly differs. Large-bowel obstruction in adults is most often caused by colon or rectal cancer, diverticular disease, and volvulus of the colon. Obstruction from colonic volvulus results from twisting of a redundant segment of colon on its mesentery. Obstruction from adhesive bands, commonly seen in the small bowel, is extremely uncommon in the colon.

An important element of clinical expression of large-bowel obstruction is ileocecal valve competence. If it is incompetent, signs and symptoms are essentially indistinguishable from small-bowel obstruction. If the ileocecal valve is competent, as in approximately 75% of patients, a “closed loop” occurs between the ileocecal valve and the obstructing point distally in the colon or rectum. Massive colonic distension often results.

Evaluation of Large-Bowel Obstruction

Similar signs and symptoms for all etiologies include lack of flatus, obstipation, and abdominal distention with occasional nausea and vomiting. Symptoms that may be diagnostically significant include abrupt onset of symptoms (suggestive of an acute obstructive event), changes in stool caliber (raising suspicion for carcinoma), and history of left lower quadrant pain over multiple episodes (suggestive of diverticulitis or a diverticular

stricture). It is critical to distinguish between complete large-bowel obstruction and partial large-bowel obstruction. Patients with complete obstruction have obstipation and no flatus or stool passage for many hours.

Physical examination should place special emphasis on the abdominal and rectal exam: abdominal inspection, auscultation, percussion, and palpation; evaluation of bowel sounds, tenderness, rigidity, guarding, any mass or fullness; or any signs of hernia. On rectal exam, assess the contents of the anal vault (presence of gas or feces or collapsed), stool consistency, and presence of a mass or other lesion. A thorough history and physical exam will determine the most appropriate diagnostic studies to order.

Free air under the diaphragm on a chest radiography would indicate perforation. Flat and upright abdominal films can distinguish constipation or impaction from bowel obstruction. Plain films may also help localize the site of obstruction (large vs. small bowel). Sigmoid volvulus may have a coffee-bean appearance or a “bent-inner tube” sign on the abdominal films (Figure 15-14). Air seen within the bowel wall (pneumatosis) on radiographs is an ominous sign and suggests colonic ischemia.



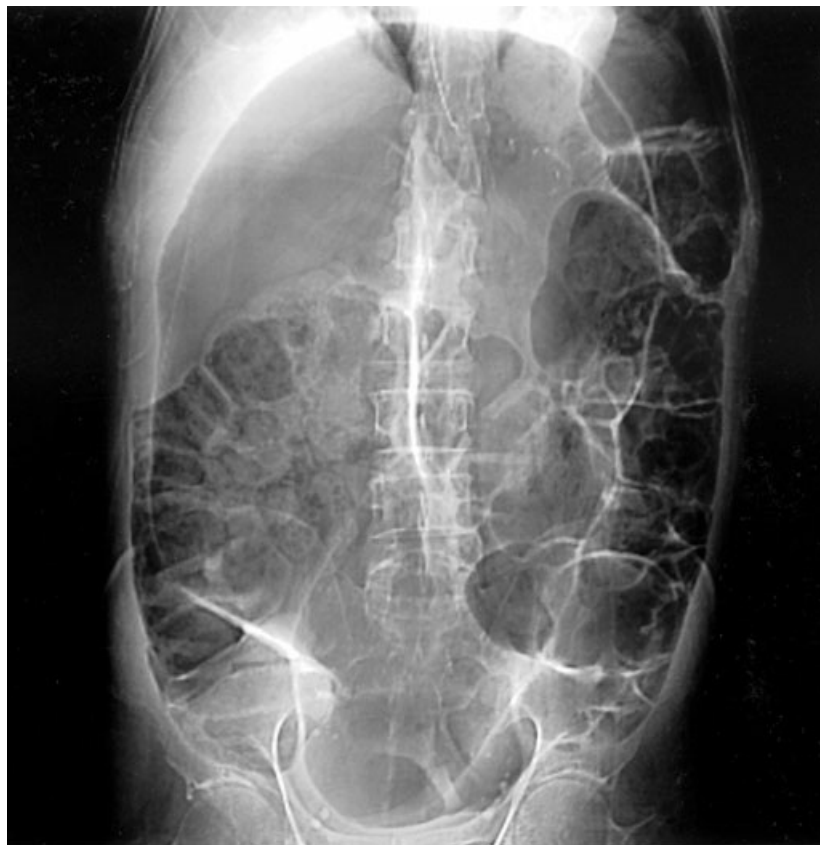

Figure 15-14 Volvulus of the sigmoid colon.

The use of a water-soluble contrast enema can confirm the diagnosis of colonic obstruction and identify the exact location. Contrast enema with water-soluble contrast (e.g., Gastrografin) revealing a column of contrast ending in a “bird’s beak” is suggestive of colonic volvulus. Barium should never be given in the presence of suspected colonic obstruction or perforation.

CT scanning is often the imaging modality of choice if a colonic obstruction is clinically suspected; this imaging modality can confirm the diagnosis and identify the cause of large-bowel obstruction (Figure 15-15).

Contrast-enhanced CT (oral and IV) can help delineate between partial and complete obstruction, ileus, and small-bowel obstruction, as well as exclude large-bowel obstruction. Because of the risk of aspiration and pneumonitis, oral water-soluble contrast should be used judiciously if a complete obstruction is suspected.

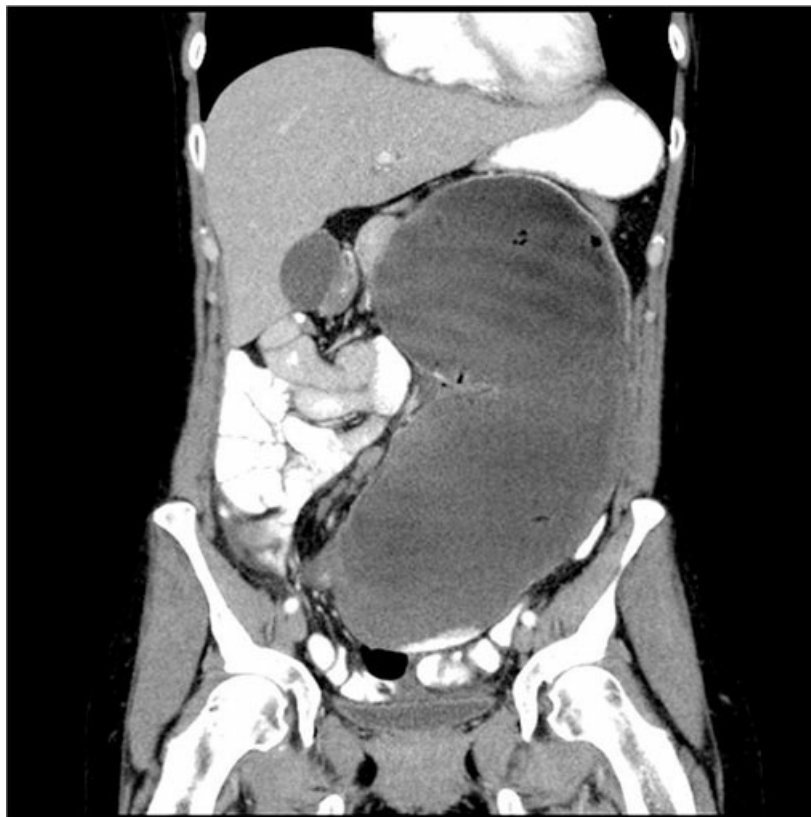

Figure 15-15 Computed tomography scan of a cecal volvulus.

Treatment of Large-Bowel Obstruction

Initial therapy includes volume resuscitation and electrolyte repletion with timely surgical consultation. A nasogastric tube should be considered for patients with significant intestinal distention and/or vomiting. Surgical intervention is almost always indicated for patients with complete obstruction. Those with partial obstruction may often be treated by nasogastric decompression, NPO, and IV fluids with some resolution of the acute obstruction. This may allow patients with partial large-bowel obstruction to be prepared for surgery and potentially avoid a colostomy.

Emergency laparotomy is undertaken for acute large-bowel obstruction with cecal distension beyond 12 cm, severe tenderness, evidence of peritonitis, or generalized sepsis. Perforation caused by volvulus, obstructing cancers, or diverticular strictures often requires laparotomy, usually with resection and diverting colostomy. Patients with a large-bowel obstruction due to cancer and without peritonitis may undergo endoscopic colonic stent placement that allows decompression without the need for urgent surgery and colostomy.

COLONIC VOLVULUS

Common presenting symptoms of both sigmoid and cecal volvulus include abdominal cramping, pain, nausea,

vomiting, and obstipation. On physical examination, there is typically abdominal distension, tenderness, and often an empty rectum on digital examination. The duration ranges from a few hours to several days, with acute presentations more common with cecal volvulus and indolent presentations more common with sigmoid volvulus. Sigmoid volvulus classically presents in older patients, often with a history of constipation or dementia.

Imaging should occur early in the course of suspected volvulus because it may rapidly lead to a diagnosis. Plain abdominal radiographs are useful in the initial evaluation of suspected colon volvulus. Sigmoid volvulus may appear as dilated colon loop arising from the pelvis and extending to the diaphragm in the shape of a coffee-bean or bent-inner tube. Typically, cecal volvulus produces large- and small-bowel obstruction. Radiographs reveal a markedly distended loop of bowel extending from the right lower quadrant to the left upper quadrant. The small bowel is distended, whereas the distal colon is decompressed.

Contrast-enhanced CT imaging is currently the preferred confirmatory diagnostic study for both cecal and sigmoid volvulus because it is noninvasive, easily obtainable, accurate for both cecal and sigmoid volvulus, and may identify incidental pathology that may be missed with plain radiographs or fluoroscopic studies. In addition, abdominal CT may facilitate the diagnosis of colonic ischemia.

In the absence of colonic ischemia or perforation, the initial treatment of sigmoid volvulus is endoscopic detorsion, which is effective in 60% to 95% of patients. After successful detorsion of the sigmoid colon, a decompression tube should, in general, be left in place for a period of 1 to 3 days to maintain the reduction, allow for continued colonic decompression, and facilitate mechanical bowel preparation. Secondary to high risk of recurrent volvulus and the risks associated with each episode, operative intervention should be strongly considered in appropriate patients during the initial admission. Of the elective operative interventions for sigmoid volvulus, sigmoid colectomy with anastomosis is the most consistently effective at preventing recurrent episodes of volvulus. Urgent sigmoid resection is generally indicated when endoscopic detorsion of the sigmoid colon is not possible and in cases of nonviable or perforated colon.

Attempts at endoscopic detorsion of cecal volvulus are generally not recommended. Cecal resection is the most consistently effective means of preventing recurrence.

ACUTE COLONIC PSEUDO-OBSTRUCTION

Acute colonic pseudo-obstruction (ACPO, also known as Ogilvie's syndrome) is a functional condition that most often affects older, hospitalized, or institutionalized patients with severe comorbid conditions or infections, or those recovering from surgery or trauma. Abdominal pain, nausea and vomiting, abdominal distension, and dilation of the ascending and transverse colons on abdominal radiographs are typical findings but are nonspecific for ACPO. Abdominal CT or water-soluble contrast enema can reliably distinguish ACPO from a mechanical large-bowel obstruction. Although most patients with ACPO have a nonemergent presentation, ischemia or perforation of the colon is reported in 3% to 15% of cases. Fever, significant leukocytosis, and cecal diameter >12 cm are factors that may be indicative of colon ischemia or perforation in ACPO.

First-line treatment for ACPO without evidence of colon ischemia or perforation and cecal diameter <12 cm is noninvasive and includes correction of electrolyte abnormalities, fluid resuscitation, minimization of

narcotics and anticholinergic medications, identification and treatment of any infection, bowel rest, and ambulation. The insertion of nasogastric and rectal tubes to facilitate intestinal decompression is considered. Oral osmotic and stimulant laxatives should be avoided because they may worsen dilation of the colon via gas production and propulsion of gas into an already dilated colon. Supportive first-line treatment leads to a resolution of 70% to 90% of ACPO.

Pharmacologic treatment with neostigmine is an appropriate next step for ACPO that does not resolve with supportive therapy. Neostigmine is an anticholinesterase drug that transiently and reversibly increases acetylcholine levels in the muscarinic receptors of the parasympathetic nervous system. In patients with ACPO, trials of IV administration of neostigmine have shown that this drug leads to a resolution of colon dilation in approximately 90% of cases. Neostigmine therapy should be administered in a setting that allows for continuous monitoring of heart rate, oxygen saturation, and frequent blood pressure measurements and has glycopyrrolate or atropine readily available for rapid use in cases of bronchospasm or bradycardia. Neostigmine should not be used in colon ischemia or perforation or in the setting of pregnancy, uncontrolled cardiac arrhythmias, or severe active bronchospasm.

Endoscopic decompression of the colon should be considered in patients with ACPO in whom neostigmine therapy is contraindicated or ineffective. Endoscopic decompression of the colon has been shown to result in initial colon decompression in 61% to 95% of cases and sustained decompression in the 70% to 90% range. To prevent the recurrence of colon dilation, more than one endoscopic decompression procedure and/or endoscopic placement of a decompression tube is often required. Colonoscopy in ACPO has a reported perforation rate of 1% to 3%. It is performed without mechanical bowel preparation with CO₂ or minimal air insufflation and minimal narcotics.

Surgery is reserved for cases of ACPO complicated by colon ischemia, perforation, or dilation refractory to nonoperative management. Persistent colon dilation refractory to nonoperative measures can be estimated to occur in approximately 10% of patients. Intraoperative decisions in ACPO should be guided by the condition of the colon and the condition of the patient. With viable, dilated colon, cecostomy or tube cecostomy is successful in 95% to 100% of patients. For ischemic or perforated colon, the choice of resection with endostomy or resection with anastomosis with or without proximal diversion is determined on a case-by-case basis.

POLYPS AND CANCER OF THE COLON AND RECTUM

Colorectal Polyps

Polyp is a morphologic term that is used to describe small mucosal excrescences that grow into the lumen of the colon and rectum. A variety of polyp types have been described, all with different biologic behaviors (Table 15-3).

TABLE 15-3 Comparison of Colorectal Polyps

Type	Frequency	Location	Malignant Potential	Treatment
Tubular adenoma	25% of adults over 50 will have an adenoma	Rectosigmoid in 20%	Low	Endoscopic excision

Villous adenoma		Rectosigmoid in 80%	High	Endoscopic excision
Hamartoma	Uncommon	Small bowel	Low; uncommon	Excise for bleeding or obstruction
Inflammatory	Uncommon, except in IBD	Colon and rectum	None	Observation
Hyperplastic	Fairly common	Stomach, colon, and rectum	None	Observation

IBD, inflammatory bowel disease.

Inflammatory polyps (pseudopolyps) are common in IBD and have no malignant potential. Hamartomas (juvenile polyps and polyps associated with Peutz-Jeghers syndrome) similarly have very low malignant potential and often spontaneously regress or autoamputate. They may be safely observed. However, polyps that fall into the general category of “adenoma” are premalignant, and appropriate vigilance is indicated. Histologically, adenomas are described as (1) tubular, (2) tubulovillous, (3) villous, or (4) sessile serrated adenoma. Villous adenomas have the highest risk of becoming malignant. Evidence for the malignant potential of adenomas includes (1) the high incidence of cancer associated with the polyps in familial adenomatous polyposis (FAP) syndrome, (2) simultaneous occurrence of cancers and polyps in the same specimen, (3) carcinogens that experimentally produce both adenomas and cancers in the same model, and (4) lower cancer risks associated with those who have polyps removed.

Clinical Presentation and Evaluation of Polyps

Polyps are usually asymptomatic but occasionally bleed enough to cause the patient to seek medical evaluation. They are most commonly detected during routine colonoscopic surveillance (Figure 15-16). Occasionally, a family history of polyps causes the patient to seek endoscopic screening.



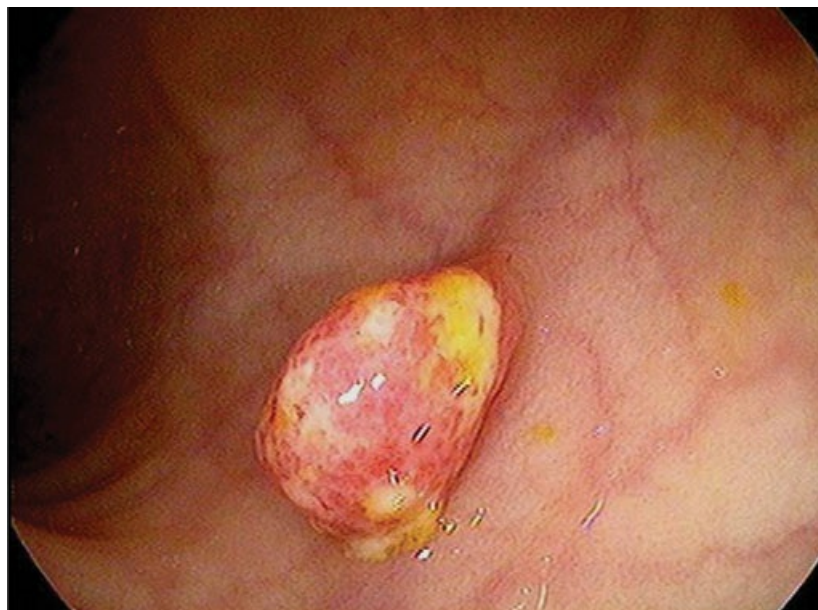

Figure 15-16 A polyp detected during colonoscopy.

Treatment of Polyps

The treatment of colonic polyps involves colonoscopic polypectomy. This allows for pathologic analysis and correct assignment of polyp type. Occasionally, a large or flat polyp cannot be safely removed colonoscopically, and a segmental resection of the colon is done if biopsy confirms the lesion to be an adenoma. For disease conditions that are characterized by extensive polyposis (e.g., FAP syndrome), the operation most commonly performed is total colectomy.

Cancer of the Colon and Rectum

Cancer of the colon and rectum is a major cause of death in the United States. According to the American Cancer Society, it is the third most common cancer among men and women and estimates that over 55,000 people die of this disease annually. Approximately 140,000 to 145,000 new cases are identified every year. The great majority of colorectal cancers occur sporadically, without a known genetic mutation. Although a large number of factors are associated with the development of this disease, theories about its etiology center on the impact of intraluminal chemical carcinogenesis. There are various theories as to whether these carcinogens are ingested or are the result of biochemical processes that occur within the bowel lumen. Geographic epidemiologic studies show that certain populations have a very low incidence of cancer of the colon and rectum, apparently as a result of identifiable dietary factors (e.g., high fiber, low fat), although social customs and a lack of environmental carcinogens cannot be excluded. Certain health agencies promote a low-fat, high-fiber diet as protective against cancer of the colon and rectum. Chemoprevention by ingestion of such agents as carotenoids and other antioxidants has been suggested, but the efficacy of this measure is unproven. There is some evidence that prostaglandin inhibitors such as aspirin and sulindac significantly lower the risk of adenomatous polyp formation and colon cancer when taken on a regular basis.

Approximately 6% of all colorectal cancers are caused by a familial cancer syndrome with a known genetic mutation that may be inherited. FAP syndrome accounts for 1% of colorectal cancer and is caused by a mutation of the APC gene. Patients present with adenomas in adolescence and progress to carpeting of the colon with adenomas. Surgery can be performed to remove the colon and rectum and eliminate the risk of cancer. Hereditary nonpolyposis colon cancer (HNPCC), or Lynch syndrome, accounts for 5% of colon cancers. It is caused by mutations of the mismatch repair genes *MLH1*, *MSH2*, *MSH6*, and *PMS2*. Patients tend to develop right-sided colon cancers in their 30s or 40s and are at high risk for additional cancers such as endometrial and urothelial.

Most colorectal cancers occur on the left side of the colon, in the sigmoid and rectum (Figure 15-17), although recent studies suggest a slow shifting to right-side lesions. Synchronous (simultaneously occurring) tumors develop in 5% of patients, whereas 3% to 5% of patients have metachronous tumors (a second tumor developing after resection of the first). The peak incidence of colon cancers occurs at approximately 70 years of age. The incidence begins to increase in the fourth decade of life, and 90% of colorectal cancers develop after the age of 50.

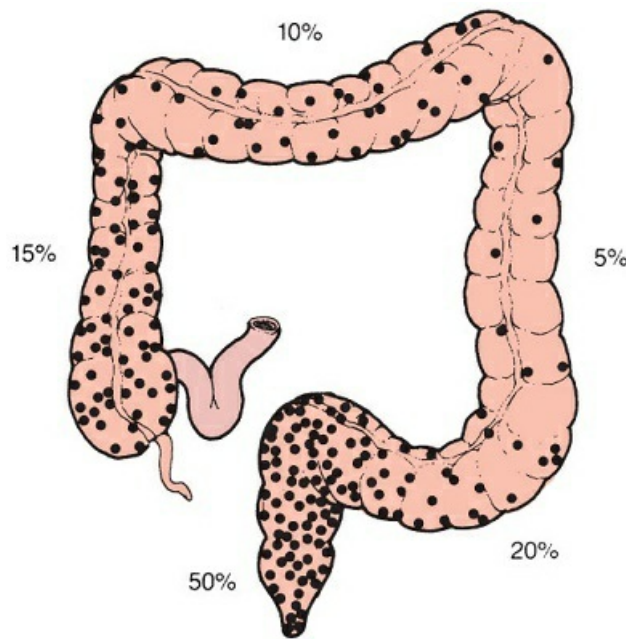

Figure 15-17 Frequency distribution of adenocarcinoma of the colon and rectum.

Screening for Colon and Rectal Cancer

Of all GI cancers, more progress has been made in improving cure rates in colorectal cancer than in any other. Currently, according to the National Cancer Institute's Surveillance, Epidemiology, and End Results Program database, the 5-year survival rate is 65%. There is little question that this improvement is partly due to effective screening that can find cancers at an early stage or prevent cancer by removing adenomatous polyps. For the purpose of colorectal cancer screening, patients are classified as average or high risk. High-risk patients have a family history of colon cancer in a first-degree relative, a personal history of adenomatous polyps, a history of IBD, or a known familial cancer syndrome (FAP or HNPCC). Patients with none of these risk factors are determined to be average risk.

Beginning at age 50, average-risk individuals should follow one of these screening options:

Tests That Find Both Polyps and Cancer

Flexible sigmoidoscopy every 5 years*

Colonoscopy every 10 years

CT colonography (virtual colonoscopy) every 5 years* (Figure 15-18)

Tests That Mainly Find Cancer

Fecal occult blood test (FOBT) every year*

Fecal immunochemical test every year*

Stool DNA test (sDNA), interval uncertain*

**Colonoscopy should be done if test results are positive.*

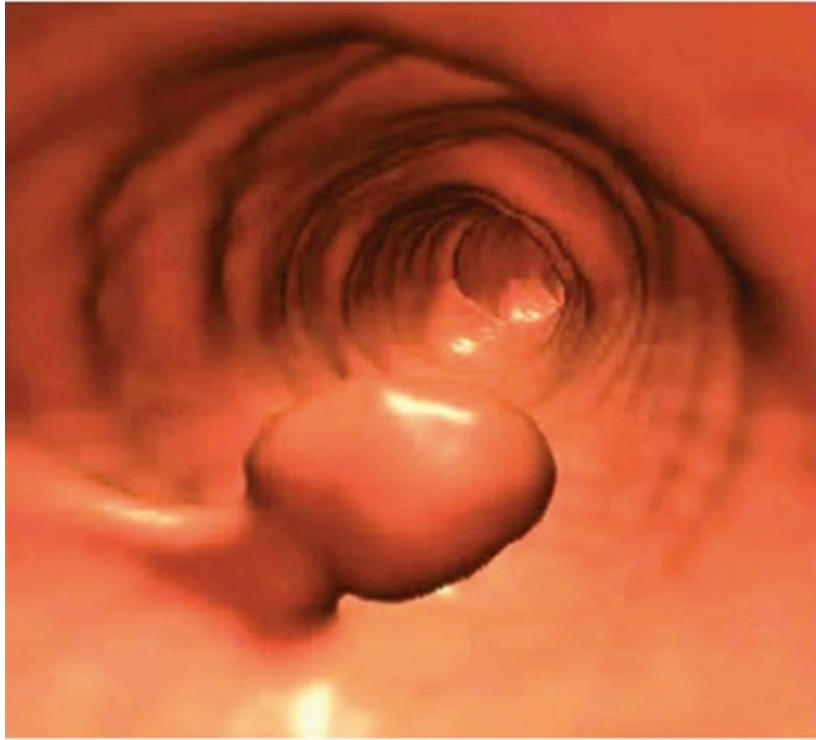

Figure 15-18 A polyp found on computed tomography colonography.

High-risk patients need to undergo colonoscopy. Patients with a first-degree relative with colon cancer will typically begin colonoscopy 10 years before the age of diagnosis of cancer for their family member or the age of 50, whichever comes first. Patients with a history of polyps will have colonoscopy at an interval shorter than 10 years and depending on the number of polyps and histologic type. Patients with IBD for 10 years or more should begin annual colonoscopic surveillance with biopsies.

Clinical Presentation and Evaluation of Colon and Rectal Cancer

The clinical signs and symptoms of colorectal cancer are determined largely by the anatomic location. Cancers of the right colon are usually exophytic lesions associated with occult blood loss, resulting in iron deficiency anemia (Table 15-4). Because of the liquid nature of stool in the right colon, the tumor may remain asymptomatic until quite advanced. Cancers that arise primarily in the left and sigmoid colon (Figure 15-19) are more likely to cause macroscopic rectal bleeding (see Table 15-4) and altered bowel habits with signs of partial obstruction (increased difficulty defecating, abdominal bloating, decrease in stool caliber, and increased frequency of small-volume bowel movements). Cancers of the rectum may cause a symptom complex of rectal bleeding, obstruction, and, occasionally, alternating diarrhea and constipation. Tenesmus (the continued or recurrent sensation of the need to have a bowel movement) occurs with far advanced disease. Any patient older than 30 with a change in bowel habits, iron deficiency anemia, or rectal bleeding should undergo a complete examination of the colon and rectum by colonoscopy.



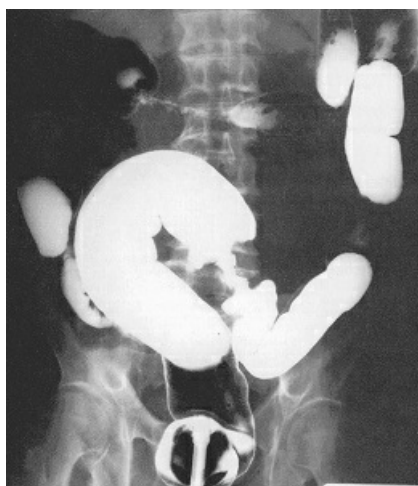

Figure 15-19 Barium enema demonstrating carcinoma of the sigmoid colon with a classic “apple core” lesion.

TABLE 15-4 Symptoms of Colon and Rectal Cancers

Symptom	Site of Cancer		
	Right Colon	Left Colon	Rectum
Weight loss	+	+/-	+/-
Mass on abdominal exam	+	0	0
Rectal bleeding	0	+	+
Obstruction	0	+	+

Patients who are diagnosed with adenocarcinoma of the colon or rectum undergo a staging workup. Staging is the phase at which the approach to colon and rectal cancer begin to diverge. Staging for both includes CT scans of the chest, abdomen, and pelvis to rule out distant metastatic disease. Common sites for metastasis are the liver and lung. Staging blood work includes a carcinoembryonic antigen (CEA). Results of the antigen study are elevated in many GI malignancies and, although it is not specific for colorectal cancer, it may be useful in following patients after resection to detect recurrence. Staging for rectal cancer includes an additional study, typically an MRI or ultrasound, to assess the depth of tumor invasion in the bowel wall and the involvement of lymph nodes.

Treatment of Colon and Rectal Cancer

The initial step in the treatment of colon cancer is surgery. The segment of colon containing the cancerous lesion and a length of normal colon on either side is excised along with its mesentery. Inclusion of the mesentery allows for removal of the lymph nodes draining the segment of colon containing the tumor (Figure 15-20). Removal of the lymph nodes is important because 30% of colon cancers will have spread to the regional mesenteric lymph nodes at the time of diagnosis. After removal of the segment of colon and mesentery, the bowel ends are joined back together, typically without the need for a stoma.

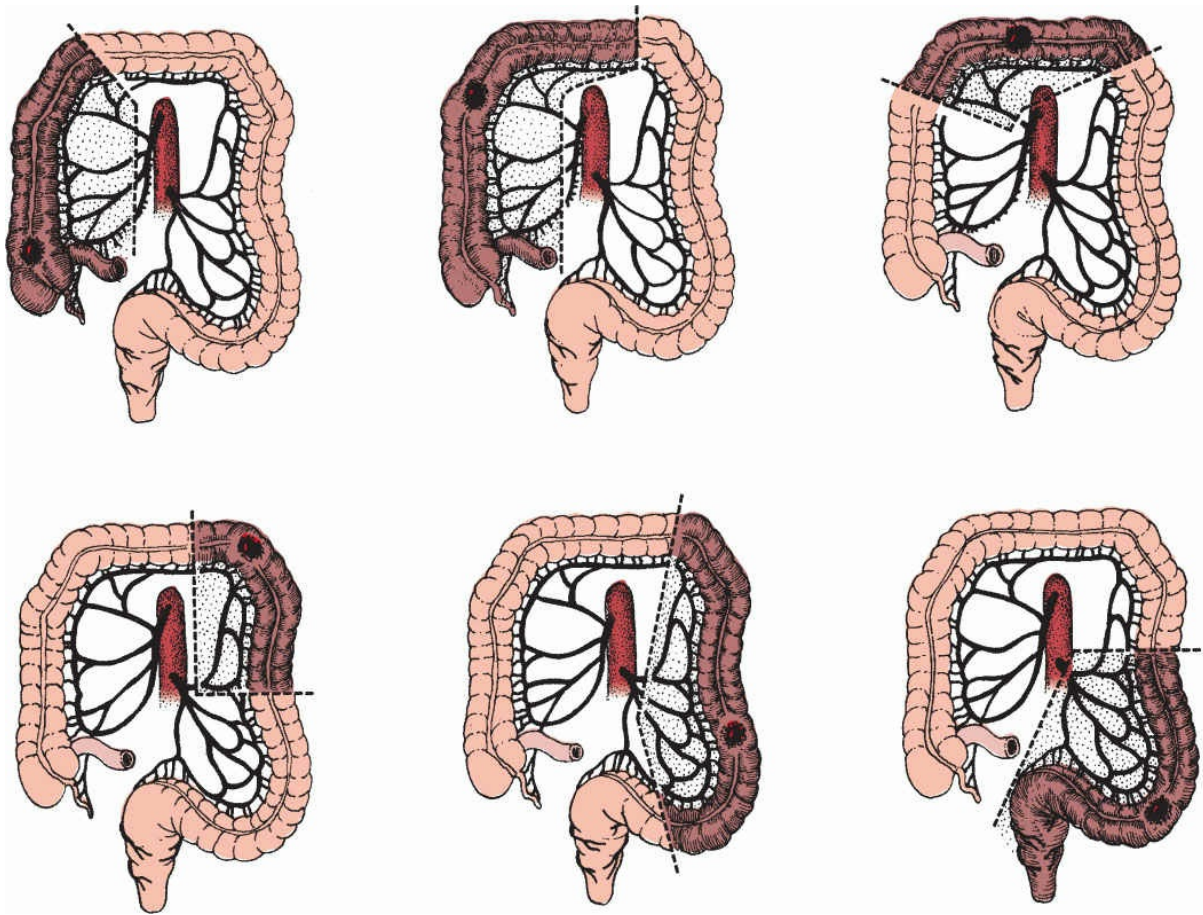

Figure 15-20 Indicated operative resection for colon cancer in different sites. The boundaries of the resection are dictated by lymphatic drainage patterns that parallel the blood supply.

Rectal cancers that are found on staging pelvic MRI or ultrasound to invade through the rectal wall (T3 or T4) or have lymph node involvement are initially treated with chemotherapy and radiation. The intent of this neoadjuvant (before surgery) treatment is to reduce the size of the tumor and lower the chance of local recurrence in the suture. There may also be a survival benefit to this approach. After 6 weeks of chemotherapy and radiation, the patient is allowed to recover for 8 to 12 weeks. During this time, the cancer will often continue to regress and respond to the treatment it has received. Surgery is then performed.

Surgery for rectal cancer is an LAR with primary anastomosis. The rectum is removed with a gross margin distal to the tumor of 1 cm. Total mesorectal excision is an important part of this technique in which all perirectal fat containing lymph nodes is removed with the cancer. The low-lying nature of the anastomosis and the effects of radiation make these anastomoses high risk for leakage. Anastomotic leakage carries devastating consequences of sepsis, multisystem organ failure, and the possibility of permanent stoma. Therefore, most LAR anastomoses are protected with a temporary proximal diverting stoma. When a rectal cancer invades the sphincters of the anal canal, an APR with permanent end sigmoid colostomy is indicated.

Recent developments in minimally invasive surgery involving the use of the laparoscope suggest that laparoscopic resection of colon cancers can be done safely and effectively. A number of studies show that the operation can be done with resection of an acceptable number of lymph nodes. The procedure is usually done with a small abdominal incision to facilitate removal of the bowel containing the tumor and to assist in the

anastomosis. Further experience is needed to determine whether laparoscopy can be done safely and with the same oncologic results for the resection of rectal tumors.

Occasionally, patients may present with acute large-bowel obstruction because of a colon or rectal cancer. In some of these cases, metallic stents can be placed endoscopically or with fluoroscopic guidance. When successfully placed, the stents prevent the need for emergency surgery and colostomy by opening the obstructed colon. This can serve as a bridge to elective resection or palliation if the patient has advanced metastatic disease.

The specimen removed in the operating room for a colon or rectal cancer is sent to the pathologist for staging (Table 15-5). Stages 1 and 2 colon cancer is considered adequately treated with surgery alone. Chemotherapy is typically recommended for patients with stage 3 colon cancer and stage 2 and 3 rectal cancer. The use of adjuvant therapies in the treatment of colon and rectal cancer generated considerable research in the last several decades. Studies have demonstrated that 5-FU used in combination with levamisole or leucovorin lowers the mortality rate in patients with stage 3 tumors. The recent development of a new chemotherapeutic agent, oxaliplatin, has excited GI oncologists because it appears to be twice as effective as 5-FU alone in reducing cancer recurrence in high-risk patients as well as treating patients with metastatic colorectal cancer. Currently, 4 to 6 months of adjuvant (after surgery) 5-FU, leucovorin, and oxaliplatin (FOLFOX) is the standard of care. A number of new biologic agents show promise in achieving even better results especially with hepatic metastases (bevacizumab, irinotecan, and cetuximab).

TABLE 15-5 TNM Staging System

Primary Tumor (T)	
TX	Primary tumor cannot be assessed
T0	No evidence of primary tumor
Tis	Carcinoma in situ; intraepithelial tumor or invasion of the lamina propria
T1	Tumor invading the submucosa
T2	Tumor invading the muscularis propria
T3	Tumor invading through the muscularis propria into the subserosa, or into nonperitonealized pericolic or perirectal tissues
T4	Tumor directly invading other organs or structures or perforating the visceral peritoneum
Regional Lymph Nodes (N)	
NX	Regional lymph nodes cannot be assessed
N0	No regional lymph node metastasis
N1	Metastasis in 1–3 pericolic or perirectal lymph nodes
N2	Metastasis in ≥ 4 pericolic or perirectal lymph nodes
N3	Metastasis in any lymph node along the course of a named vascular trunk or metastasis to ≥ 1 apical node (when marked by the surgeon)
Distant Metastasis (M)	
MX	Presence of distant metastasis cannot be assessed

M0	No distant metastasis
M1	Distant metastasis

Prognosis for Colon and Rectal Cancer

Once patients have recovered from surgery and any indicated adjuvant chemotherapy, they enter into follow-up surveillance. Most recurrences occur in the first 18 to 24 months and surveillance is, therefore, front-loaded. Most guidelines recommend history, physical exam, and CEA every 3 months for the first 2 years and every 6 months for the next 3 years. The use of CEA is well established, with recurrence suggested not only by the absolute level of this antigen, but also by a progressive rise. A progressive rise mandates a complete evaluation of the patient, including CT of the chest, abdomen, and pelvis. Colonoscopy is routinely performed at 1 and 4 years postoperatively and then every 5 years thereafter. CT scans of the chest, abdomen, and pelvis are done annually in those patients at high risk (stage 3) for recurrence. The prognosis of colon and rectal cancer depends on the stage classification detailed in Table 15-5. The most important prognostic variable is lymph node involvement. For patients who have recurrences, the combination of chemotherapy, embolization of liver metastases, and occasionally resection of isolated recurrences can lead to a median survival of 2 years.

ANUS AND RECTUM

Presentation and Evaluation of Anorectal Pathology

The anus and rectum are sites of many conditions that cause pain, protrusion, bleeding, discharge, or a combination of these. Most people complain generally about their “hemorrhoid problem” and are unaware of any pathology other than hemorrhoids (fissure, abscess, pruritus, fistula, condyloma, cancer, etc.) that may affect the anal area. It is up to the physician to distinguish among various pathologies that may present similarly. A complete history suggests the diagnosis in more than 80% of the cases and guides the subsequent exam.

Examination of the perianal and rectal area is an integral part of every physical examination. The exam should be described in advance and a chaperone should be offered. The importance of gentleness and empathy cannot be overemphasized. The patient may be placed in the lateral decubitus, knee chest, or prone-jackknife position. The buttocks are spread and note is made of any pain with spreading and any visible lesions. The patient should be asked to Valsalva to simulate a bowel movement and to induce any prolapse. Gentle parting of the buttocks allows inspection that may show fissures, skin tags, hemorrhoids, fistulae, tumors, and dermatologic or infectious conditions. Gentle digital examination may show tumors, polyps, fluctuation, and sphincter weakness.

Anoscopic examination is mandatory because many visible lesions are not palpable. It may be deferred, however, in the presence of acute pain. The anoscope is a beveled instrument used to examine the anal canal. It allows better detection of more distal lesions than the rigid or flexible proctosigmoidoscope. Flexible sigmoidoscopy and colonoscopy, however, are the instruments of choice for a proper evaluation of the rectum because they allow for the best exact localization of rectal lesions. Preparation is minimal, with the use of an enema prior to examination.

Rectal Prolapse (Procidentia)

Rectal prolapse is intussusception of a full-thickness portion of the rectum through the anal opening. This condition occurs most commonly in thin, asthenic women who have weak rectal attachments and may involve from 4 to 20 cm of rectum protruding through the anal opening. The entity must be distinguished from mucosal prolapse, which is eversion through the anal opening of 2 to 3 cm of rectal mucosa that is not full thickness. They can be distinguished by the concentric, circumferential mucosal folds seen in true prolapse compared with the radial pattern of folds seen in mucosal or hemorrhoid prolapse (Figure 15-21).

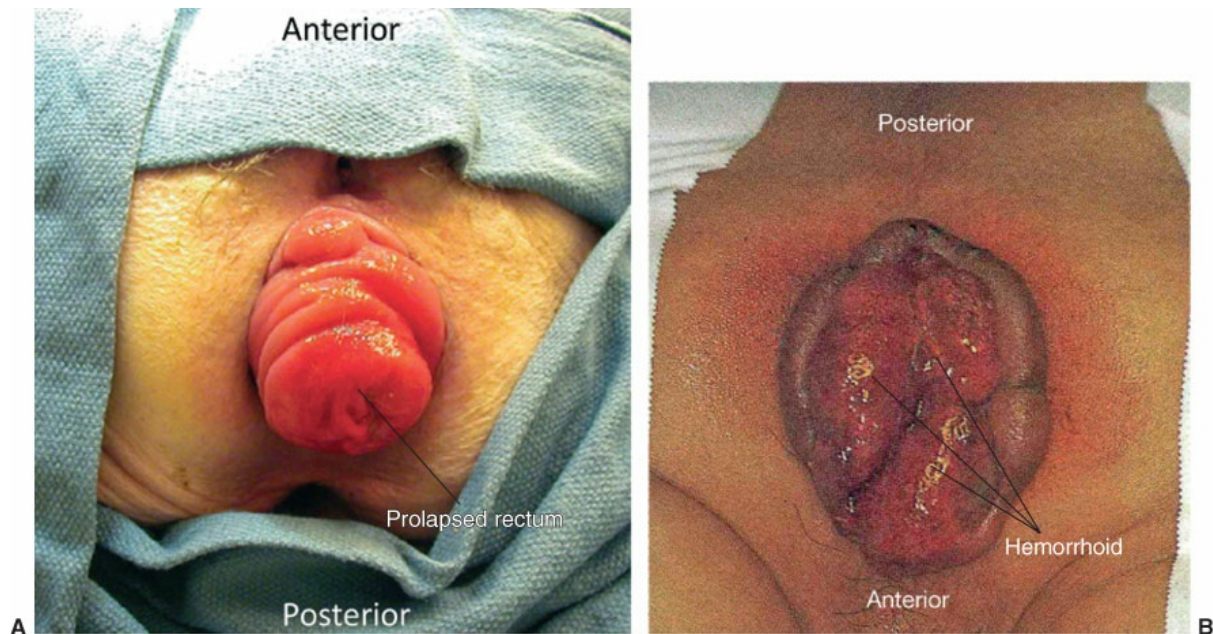

Figure 15-21 A, True rectal prolapse is characterized by concentric, circumferential mucosal folds. B, Mucosal prolapse is characterized by radial folds separating the mucosa. (Reprinted with permission from Albo D, Mulholland MW. *Operative Techniques in Colon and Rectal Surgery*. 1st ed. Philadelphia, PA: Wolters Kluwer Health; 2015.)

Clinical Presentation and Evaluation of Rectal Prolapse

Symptoms of prolapse include rectal pain or pressure, mild bleeding, incontinence, mucous discharge, and a wet anus. On rare occasions, the prolapse cannot be reduced and ischemia results. The prolapse commonly occurs after each bowel movement and must be manually reduced.

Treatment of Rectal Prolapse

Management of rectal prolapse involves an intra-abdominal procedure including sigmoid resection (redundant bowel) with rectopexy (suturing the bowel wall to the presacral fascia to immobilize it). Recurrence rates are <5% if the procedure is correctly performed. For high-risk patients, a procedure can be done in which the entire resection is done through the perineum, but recurrence rates are much higher. The treatment of mucosal or hemorrhoid prolapse is excisional hemorrhoidectomy.

Hemorrhoids

Hemorrhoids are normal vascular cushions that line the anal canal. Hemorrhoids are classified as either internal or external and are usually found in three constant positions: left lateral, right anterior, and right posterior. It is preferable to refer to the actual anatomic position of any anorectal process. With the “o’clock” system, 12 o’clock varies depending on the patient’s position during an exam and the practitioner’s conventions.

Internal hemorrhoids originate above the dentate line; external hemorrhoids are located below the level of the dentate line. With sudden increases in abdominal pressure, such as with sneezing or coughing, the hemorrhoid tissue rapidly fills with blood and provides an added physical barrier to prevent leakage of gas or stool from the rectum.

Hemorrhoid disease, which most often causes hemorrhoid protrusion or bleeding, is usually precipitated by constipation and straining at stool. Pregnancy, increased pelvic pressure (ascites, tumors), portal hypertension, and excessive diarrhea may influence the development of hemorrhoid symptoms.

Because the rectal mucosa above the dentate line is insensate, bleeding from internal hemorrhoids is usually painless. Conversely, external hemorrhoids are covered by richly innervated anoderm and usually cause pain when thrombosis occurs.

Clinical Presentation and Evaluation of Hemorrhoids

A careful history that delineates exactly what symptoms a patient is attributing to his or her hemorrhoids is essential. The relation of symptoms to bowel movements, the consistency of stool that is normally passed, the presence of pain, and prolapse of tissue should all be elucidated. The length of time a patient spends on the toilet and whether he or she strains can represent modifiable behavior that can substantially improve symptoms. The presence of blood, either with wiping, along the side of a hard stool, or mixed with the stool can help distinguish between hemorrhoid bleeding, bleeding from a fissure, or bleeding from a cancer.

A patient with symptomatic internal hemorrhoids will typically complain of painless bright red bleeding, often seen with wiping or as drops of blood in the toilet. Rarely is the volume of blood enough to cause anemia. Patients may also have tissue prolapse. First-degree internal hemorrhoids do not prolapse; the anoscope must be used to visualize them. Second-degree internal hemorrhoids prolapse with defecation and return spontaneously to their anatomic position. Third-degree internal hemorrhoids prolapse with defecation and require manual reduction. Fourth-degree hemorrhoids are not reducible (Figure 15-22). It can be helpful to examine a patient who is sitting on the toilet and straining; this allows for a more reliable assessment of the degree of internal prolapse or external engorgement that is occurring.

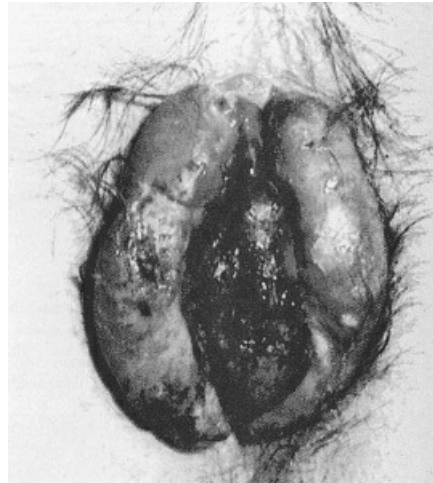

Figure 15-22 Fourth-degree hemorrhoids associated with thrombosis.

External hemorrhoids may become engorged and uncomfortable after bowel movements, but they do not bleed. Occasionally, blood may clot within the external hemorrhoids and this thrombosis causes acute pain and a palpable, tender, tense, often purple-blue mass adjacent to the anal verge.

Treatment of Hemorrhoids

Treatment is based on the presence of symptoms and the degree of disease (Table 15-6). Asymptomatic hemorrhoids are best left alone; cosmetic treatment is not indicated. Bulk-forming agents (e.g., psyllium derivatives), adequate water intake, avoidance of constipation, and limiting time seated on the toilet or straining are recommended. First-degree internal hemorrhoids are treated with topical agents or, if bleeding, with injection sclerotherapy or infrared coagulation. Tight rubber bands may be placed around the base of large first- or second- and some third-degree internal hemorrhoids. Banding is done in the ambulatory setting with an anoscope and induces ischemia and sloughing of the excess hemorrhoid tissue. Formal surgical hemorrhoidectomy is used for fourth-degree hemorrhoids, for mixed third-degree hemorrhoids with a large external component, and in some emergency situations (e.g., an acute hemorrhoid attack with gangrene, severe ulceration). Procedures vary from excision to hemorrhoidopexy.

TABLE 15-6 Internal Hemorrhoids: Classification and Treatment

Degree	Definition	Treatment
First	Bulge in the anal canal lumen; does not protrude outside the lumen Painless bleeding	<i>Asymptomatic:</i> Take bulking agents or stool softeners; increase water intake; avoid constipation, straining, and prolonged sitting on the toilet
		<i>Symptomatic:</i> same treatment as asymptomatic; rubber-band ligation
Second	Protrudes with defecation Reduces spontaneously	Conservative management (see above) or rubber-band ligation
Third	Protrudes with defecation Must be reduced manually	<i>Selected cases:</i> rubber-band ligation
		<i>Mixed, including enlarged external hemorrhoids:</i> surgical hemorrhoidectomy
Fourth	Unable to be reduced	Surgical hemorrhoidectomy

External hemorrhoids usually cause few problems. Contrary to popular belief, hemorrhoids do not itch or burn; it is the perianal skin that is the site of pruritus ani. However, large external hemorrhoids may interfere with perianal hygiene and thus be indirectly associated with pruritus. In these cases, excision may be indicated. It is usually done under local anesthesia with sedation.

Thrombosed external hemorrhoids are self-limited and typically resolve over 7 to 10 days; creams, suppositories, and topical adjuncts provide no benefit. If the patient is seen in the first 24 to 48 hours after thrombosis, treatment consists of excision of the thrombosed hemorrhoid under local anesthesia. If the patient is seen later in the course of the disease, spontaneous resolution is usually underway and conservative treatment is indicated. Sitz baths, nonsteroidal anti-inflammatory drugs (NSAIDs), acetaminophen, and application of ice are recommended. Donut cushions are to be avoided because they simply increase the pressure at the anus and result in increased swelling and pain. Rarely, the skin overlying the thrombus will ulcerate. This is an indication for excision.

Anorectal Abscess

Anorectal abscesses are infections that commonly occupy the perianal and ischiorectal spaces and infrequently in the intersphincteric, supralelevator, and deep postanal regions. Anorectal abscesses occur at any age, with peak incidence among 20- to 40-year-olds. In general, the abscess is treated with incision and drainage, either at the bedside or in the operating room. Fistula-in-ano is a subcutaneous tunnel or tract that communicates between the perineal skin and the anal canal. In patients with an anorectal abscess, some will present with a concomitant fistula-in-ano. Approximately a third will be diagnosed with a fistula in the months to years after abscess drainage.

Anorectal abscesses are believed to start with obstruction of the glands located at the base of the columns of Morgagni, or anal crypts, at the dentate line. The term *cryptoglandular origin* distinguishes these from abscesses or fistulae related to CD, obstetric complications, or iatrogenic trauma.

Presentation and Evaluation of Anorectal Abscess

The diagnosis of anorectal abscess is based on history and physical examination. Anorectal pain and a palpable perianal mass or swelling are common with abscesses. The onset is usually insidious with slow but progressive and relentless worsening pain over days or, rarely, even weeks. Deeper abscesses may also present with pain that is referred to the perineum, to the low back, or down the legs or buttocks. Constitutional symptoms such as fever and chills are uncommon. However, their presence may signify a more extensive infectious process and should be a cause for concern and more urgent intervention. Physical inspection and examination of the anus and perineum may reveal a mass with warmth, erythema, fluctuance, and exquisite tenderness to palpation. However, the perianal area may be normal in patients with deeper abscesses. Digital rectal examination is occasionally useful to clarify the diagnosis. Sedation or anesthesia may be needed when an examination is intolerable because of pain or tenderness. The differential diagnosis of anorectal abscess includes thrombosed hemorrhoids, pilonidal disease, hidradenitis, fissure, anal condyloma, malignancy, CD, sexually transmitted infections (STIs), and HIV proctalgia.

Laboratory studies are rarely required unless a secondary diagnosis or more complex infectious process is suspected. Superficial abscesses and simple fistulas, in general, do not require diagnostic imaging.

Alternatively, imaging with MRI or anorectal ultrasound may prove useful in the assessment of occult anorectal abscess, unusual conditions (especially STIs), and perianal CD.

Treatment of Anorectal Abscess

The primary treatment of perianal and ischiorectal abscess is surgical drainage through the perianal skin. In general, the skin incision should be kept as close to the anal verge as possible. This minimizes the length of a potential fistula, while still providing adequate drainage. Studies have demonstrated that aggressive packing of the wound created by drainage is not only unwarranted but also delays resolution.

A variation of incision and drainage uses a small catheter (e.g., Pezzer or Malecot) placed into the abscess cavity with the use of local anesthetic and a small stab incision. The drain is removed when the abscess cavity has closed, typically after 5 days. Intersphincteric, supralelevator, deep postanal space, and horseshoe abscesses require individualized complex drainage procedures.

Antibiotics should be reserved for patients with anorectal abscess complicated by significant cellulitis, systemic signs of infection, or underlying immunosuppression.

Fistula-in-Ano

Fistulae-in-ano are among the most varied and complex anorectal conditions encountered by the colorectal surgeon. An anorectal fistula is an abnormal communication between the anus at the level of the dentate line and the perirectal skin, through the bed of a previous abscess. Fistulae are named in relation to involvement of the sphincter mechanism. Intersphincteric fistulae are the result of perianal abscesses, transsphincteric fistulae are the result of ischiorectal abscesses, and suprasphincteric fistulae are the result of supralelevator abscesses. Extrasphincteric fistulae bypass the anal canal and the sphincter mechanism and open high up in the rectum.

The course, depth, degree of muscular involvement, and the exact location of the fistula all play a part in the decision of the best surgical option. A simple fistula-in-ano (relatively straight and superficial with a readily identified internal opening) in a patient with normal anal sphincter function may be treated with primary fistulotomy or unroofing of the fistula tract, allowing the fistula to heal slowly by secondary intention. Fistulotomy is an effective treatment and results in healing in over 90% of patients. Fistulotomy failures have been associated with complex types of fistula, failure to identify the internal opening, CD, and other more complex anal diseases.

Simple and complex anal fistulas may be treated with the ligation of the intersphincteric fistula tract (LIFT) procedure. The LIFT procedure involves suture closure and division of the fistula tract in the intersphincteric groove. Meta-analyses report that the standard or “classic” LIFT has resulted in fistula healing in 61% to 94% of patients, with little morbidity. The LIFT procedure may be used for both simple and complex transsphincteric fistulas.

Endoanal advancement flaps are recommended for the treatment of complex fistulae-in-ano. The flap is a sphincter-sparing technique that consists of curettage of the fistula tract, suture closure of the internal opening, and mobilization of a segment of healthy anorectal mucosa, submucosa, and muscle to cover the closed internal opening. Factors associated with failed repair include prior radiation, underlying CD, active proctitis, rectovaginal fistula, malignancy, obesity, and the number of previously attempted repairs.

When the fistula-in-ano presents with significant perianal infection, a draining seton may be placed to

control sepsis. This is typically followed by a secondary, definitive procedure. Healing rates have ranged from 62% to 100%, depending on the type of secondary procedure. Alternatively, the seton may also be left in place and tightened at intervals to allow gradual division of the sphincter, a so-called cutting seton. Although early data suggested high rates of incontinence with cutting setons, more recent studies have suggested that the rates are similar to other treatments for fistula-in-ano.

Anal Fissures

Anal fissures are the most common cause of anorectal pain that cause patients to seek medical attention. Anal fissures are longitudinal tears within the anal canal, typically from the dentate line toward the anal verge. Although external hemorrhoids may cause mild discomfort and associated symptoms such as itching and burning, they rarely cause the severe pain associated with fissures. The pain is described as sharp and knife-like. Patients often report the sense of “passing cut glass” with bowel movements. The pain varies from discomfort to disabling pain lasting from a few minutes to many hours at a time. The pain is nearly always precipitated by a bowel movement and is usually accompanied by some bright red blood seen as a streak along the side of a stool, on toilet tissue when wiping, or as drops in the toilet bowl. Fissures are thought to be secondary to local trauma, either from constipation, instrumentation, or excessive diarrhea.

The location of the fissure in the anal canal assists in the diagnosis. Most, >80%, will be located in the posterior midline, with the remainder in the anterior midline either as a free standing fissure or in conjunction with a posterior midline fissure. The posterior and anterior midlines are the watershed areas of blood supply in the anal canal, and thus, a component of ischemia is thought to participate in fissure pathogenesis. Multiple fissures or an eccentric, off-midline location suggest an alternate underlying diagnosis such as CD, STI (syphilis, lymphogranuloma venereum, and herpes), anal cancer, tuberculosis, HIV, or a hematologic malignancy.

The diagnosis of fissure can often be made solely by the patient’s history and a brief anal inspection. Anorectal inspection for an acute fissure will reveal a longitudinal tear in the mucosa, occasionally with some mild inflammation. This can often be seen solely by gently spreading the buttocks while inspecting the posterior midline. Digital examination is necessary only if the diagnosis is unclear.

Endoscopic evaluation of the proximal colon should be instituted in all patients with fissure symptoms, including pain or bleeding. Colonoscopy is recommended in all patients 30 years and older, especially if there is family history of colorectal cancer or concomitant abdominal symptoms or bowel irregularity. In the younger population, flexible sigmoidoscopy is likely sufficient unless the diagnosis of CD is suspected, when a full colonoscopy with intubation and possibly biopsy of the terminal ileum would be ideal.

Once the initial diagnosis is confirmed, immediate further workup is deferred secondary to the patient’s discomfort. About 50% to 75% of patients who have an acute anal fissure will resolve their symptoms with simple conservative measures such as sitz baths and bulking agents and adequate fluid intake to insure soft stools. Topical anesthetics or steroids may provide additional symptomatic relief. These interventions are well tolerated, with minimal to no side effects. Antibiotics are not warranted unless a concomitant infection is found. Topical calcium channel blockers (typically diltiazem or nifedipine) and topical nitrates (nitroglycerin) have been associated with healing rates of anal fissures of 65% to 95%. Side effects, particularly headaches, are less frequent with calcium channel blockers compared with nitrates.

The patient is reevaluated at approximately 1 month's time, unless symptoms worsen. If there is no resolution of symptoms, or if the patient is worsening, exam under anesthesia with biopsy is recommended. After approximately 8 weeks, the fissure may become chronic. On exam, chronicity is evidenced by a deeper fissure, with the underlying internal sphincter muscle fibers exposed. Additionally, as time goes on, the development of a sentinel pile (an external skin tag), and even a hypertrophied anal papilla will clarify the diagnosis of chronic anal fissure.

If conservative measures fail to resolve a patient's symptoms, surgical intervention should be offered. The primary surgical treatment of choice for chronic anal fissure is left lateral internal sphincterotomy (LIS). Successful healing occurs after LIS, with 95% to 98% of patients reporting moderate to complete resolution of symptoms. Anorectal seepage and incontinence is reported 5% to 10% of cases after LIS. For patients who are felt to be at a higher risk of incontinence, an anorectal advancement flap can be a safer option.

SEXUALLY TRANSMITTED DISEASES

There are over 20 diseases primarily spread by sexual means, with an annual incidence of approximately 15 million cases in the United States. Infections of the anal canal, anoderm, and perianal skin are similar to lesions in other parts of the perineum caused by the same organisms. These infections are typically the result of anal receptive intercourse but may represent contiguous spread from existing genital infections.

Difficulty in diagnosis and treatment of STIs of the anorectum is caused by several factors:

1. The signs and symptoms of infection are more organ related than organism related, so that no symptom complex or physical finding is diagnostic for many STIs.
2. The presence of more than one organism is not uncommon, especially with ulcerated lesions.
3. Distinguishing a pathogenic organism from a colonizing organism may be difficult.
4. There is a lack of rapid sensitive diagnostic tests for many STIs.

Bacterial Infections of the Anus and Rectum

Neisseria gonorrhea, a Gram-negative diplococcus, and *Chlamydia trachomatis*, an obligate intracellular bacterium, often cause infection simultaneously. Symptoms consist of tenesmus, bleeding, mucopurulent discharge, and pain. External inspection is generally unremarkable; however, erythema and superficial ulceration may occur. Anoscopy often reveals a thick purulent discharge and friable mucosa. Lymphadenopathy may develop weeks after initial infection. Large indurated matted nodes may produce a clinical picture similar to that of syphilis.

The current treatment of gonorrhea includes spectinomycin 2 g (a single intramuscular [IM] injection), other cephalosporins (ceftizoxime, cefoxitin, and cefotaxime), and quinolones. Because of the high rate of concomitant infection with chlamydia, patients treated for gonococcal infections should receive doxycycline to treat chlamydia at the same visit. Routine follow-up is no longer necessary, as treatment efficacy is nearly 100%. Patients with persistent symptoms after treatment should be followed and cultured. Sexual partners from the past 60 days should be treated, and patients should abstain from intercourse until treatment is completed and symptoms have resolved.

Syphilis is caused by the spirochete *Treponema pallidum* that can present in one of several progressive

stages: primary (chancre or proctitis), secondary (condyloma lata), or tertiary.

The primary stage of anorectal syphilis appears within 2 to 10 weeks of exposure via anal intercourse. The chancre begins as a small papule that eventually ulcerates. Anal ulcers are frequently painful and dry. Differentiation from anal fissures may be difficult. Painless but prominent lymphadenopathy is common. Proctitis from syphilis may occur with or without chancres. Hematogenous dissemination of untreated syphilis leads to a secondary stage 4 to 10 weeks after primary lesions disappear. Systemic symptoms from this infection include fever, malaise, arthralgias, sore throat, and headache. A maculopapular rash is seen on the trunk and extremities. Condyloma lata, another secondary manifestation, are gray or whitish, wart-like lesions. Diagnosis in the primary or secondary stage is made by visualization of spirochetes on dark-field microscopic exam or serologic tests. Primary and secondary syphilis are treated with a single IM injection of penicillin G. Penicillin-allergic patients are treated with doxycycline or tetracycline.

Viral Infections of the Anus and Rectum

Human papillomaviruses (HPVs) are a group of more than 200 related viruses. HPV is the most common STI in the United States. HPV is so common that nearly all men and women get it at some point in their lives, and it can be spread when an infected person has no signs or symptoms. It is spread by vaginal, anal, and oral sex.

Men and women can get cancer of mouth, throat, anus, rectum, penis, cervix, vagina, and vulva because of HPV infections. Viral subtypes 6 and 11 are the most common low-risk subtypes, whereas subtypes 16 and 18 have the greatest risk of causing anal dysplasia and anal cancer. Other HPV types are responsible for nongenital warts, which are not sexually transmitted. Vaccines are available that can prevent infection with the types of HPV that most commonly cause cancer. Their use and timing is hotly debated.

Symptoms can develop many years after being infected, making it hard to know when, and from whom, it was acquired. Presenting complaints of perianal or anal condyloma accuminata (anal warts) may include a lump, pruritus, bleeding, drainage, pain, and difficulty with hygiene. Physical examination is generally definitive for the diagnosis and shows the characteristic fleshy, cauliflower-like growths of variable size. Anoscopy is a necessary part of the evaluation. In the anal canal, the lesions tend to be small papules. Examination should focus on the genitalia, including vaginal speculum exam with vaginal, perineal, and anal Pap smear. The goal of treatment of HPV is destruction or removal of all obvious disease while minimizing morbidity, although this process does not definitively eradicate infection. Excision, cryotherapy, topical treatment with chemicals such as podophyllin or imiquimod, or fulguration of small external lesions can be performed. Larger lesions are treated by surgical excision. Lesions in HIV-positive patients and recurrent, flat, or suspicious lesions must be sent for histologic evaluation to assess for the presence of dysplasia. HPV “cure” rates for surgical excision range from 60% to 90%.

The role that HPV plays in the development of squamous-cell carcinoma (SCC) of the anus is slightly less well defined than it is in cervical cancer. Parallels can be drawn between the anal canal and the cervix, both embryologically and via epidemiology studies, but the clear cause and effect are still incompletely proven. At-risk patients include those with large or suspicious lesions, recurrent lesions, lesions resistant to treatment; men who have sex with men; and all HIV-positive patients. Both high-resolution anoscopy with biopsy and Pap smears are used as screening tools. Excisional biopsy may be used in patients with a questionable

diagnosis.

SCC of the anus has a well-defined treatment algorithm. Once biopsies and preop staging are completed, the primary treatment for most SCCs of the anal canal should be combined modality chemotherapy with mitomycin-c and fluorouracil and external beam radiation therapy (the Nigro protocol). This treatment approach cures 80% of patients. APR is reserved for patients whose tumors do not completely resolve with chemoradiation or recur. Selected cases of tumors <2 cm for which clear margins can be achieved and that do not invade the sphincter mechanism may be treated by local excision alone.

Herpes simplex virus is a DNA virus of the family Herpesviridae that includes varicella-zoster virus, Epstein-Barr virus, and cytomegalovirus. Herpes is also among the most prevalent STIs in the United States, with the seroprevalence rate estimated to be 20% for the general population. Transmission is via close contact with an individual who is shedding the virus, and infection results from the penetration of mucosal surfaces or the skin. Seroconversion may take several weeks after initial infection.

Clinical infection presents first with systemic symptoms, such as fever, headache, and myalgias, followed by local symptoms, including pain, tenesmus, rectal discharge, and pruritis. Vesicles appear over the anogenital area, increase in number and size, and eventually ulcerate and coalesce. These vesicles and ulcerations generally heal over time.

Diagnosis is frequently made with clinical evidence and can be confirmed with cultures taken from ulcerations, rectal swabs, or biopsies. The treatment of anorectal herpes includes comfort measures, such as warm soaks and oral analgesics. Antiviral treatment with oral acyclovir shortens the duration of symptoms. Severe mucocutaneous HSV infection in which the patient cannot tolerate oral medication warrants IV acyclovir.

SUGGESTED READINGS

- Feingold DF, Steele SR, Lee S, et al. Practice parameters for the treatment of sigmoid diverticulitis. *Dis Colon Rectum*. 2014;57:284–294.
- Foxx-Orenstein AE, Umar SB, Crowell MD. Common anorectal disorders. *Gastroenterol Hepatol*. 2014;10(5):294–301.
- Ross H, Steele SR, Varma M, et al. Practice parameters for the surgical treatment of ulcerative colitis. *Dis Colon Rectum*. 2014;57:5–22.
- Strong S, Steele SR, Boutros M, et al. Clinical practice guideline for the surgical management of Crohn's disease. *Dis Colon Rectum*. 2015;58:1021–1036.
- Vogel JD, Eskicioglu C, Weiser MR, Feingold DL, Steele SR. The American Society of Colon and Rectal Surgeons clinical practice guidelines for the treatment of colon cancer. *Dis Colon Rectum*. 2017;60:999–1017.

Sample Questions

Questions

Choose the best answer for each question.

1. A 52-year-old woman has never undergone any colorectal cancer screening. Her mother had colon cancer at the age of 63. What screening test would be most appropriate for the patient?
 - A. Fecal occult blood testing
 - B. Fecal DNA testing
 - C. CT colonography
 - D. Flexible sigmoidoscopy
 - E. Colonoscopy
2. A patient with rectal cancer undergoes LAR with primary anastomosis and temporary proximal diverting stoma. The purpose of a temporary proximal diverting stoma is
 - A. to reduce local recurrence of the cancer.
 - B. to avoid further surgery.
 - C. to reduce the risk of anastomotic leak.
 - D. to avoid the need for chemotherapy after surgery.
 - E. to reduce the use of radiation.
3. A patient undergoes right colectomy for cancer. The pathologic staging reveals T3N1 (invasion of the muscularis propria with 2 of 26 lymph nodes positive for cancer). What is the most appropriate next step in treatment?
 - A. Colonoscopy
 - B. Chemotherapy
 - C. Radiation
 - D. CT scan of the abdomen/pelvis
 - E. MRI of the liver
4. A 45-year-old man complains of 6 months of intermittent blood in the stool, fatigue, and vague right-sided abdominal pain. The most appropriate next test would be
 - A. CEA.
 - B. complete blood count (CBC).
 - C. FOBT.
 - D. CT colonoscopy.
 - E. colonoscopy.
5. A 38-year-old woman undergoes normal spontaneous vaginal delivery. One day later, she notes the acute onset of an excruciatingly painful bump next to the anal opening. Exam of the perineum reveals a tense, blue, tender, 2-cm mass adjacent to the anus. The best treatment would be
 - A. NSAIDs.
 - B. topical hydrocortisone.
 - C. sitz baths.
 - D. excision.
 - E. biopsy.

Answers and Explanations

1. Answer: E

Patients with a history of colon cancer in a first-degree relative are at high risk for colon cancer. High-risk patients must be screened with colonoscopy. The other screening options would be appropriate for an average-risk patient (negative family history of cancer, negative personal history of polyps or IBD or known inherited familial cancer syndrome). For more information on this topic, please see the section on Screening for Colon and Rectal Cancer.

2. Answer: C

The most feared complication after bowel resection is anastomotic leak. Anastomotic leak usually requires reoperation and creation of a stoma that may be permanent, and usually results in sepsis and multisystem organ failure. Anastomoses created after LAR are usually low in the pelvis and attached to radiated tissue; these factors make them high risk for leak. Temporary proximal diverting stoma reduces this risk, but does require further surgery to close. Temporary stoma has no impact on the need for radiation or chemotherapy, or on the risk of local recurrence. For more information on this topic, please see the section on Treatment of Colon and Rectal Cancer.

3. Answer: B

This patient has positive lymph nodes, which makes the cancer stage 3. Stage 3 patients benefit from adjuvant chemotherapy. Adjuvant chemotherapy, typically with FOLFOX, increases 5-year survival by 10% to 15% to approximately 75%. Colonoscopy and CT scan of the abdomen/pelvis are important parts of cancer surveillance, but are not done until 1 year after surgery. Radiation is part of the treatment for rectal cancer, not colon cancer. An MRI of the liver is not part of the treatment or surveillance for colon cancer. For more information on this topic, please see the section on Treatment of Colon and Rectal Cancer.

4. Answer: E

This patient has symptoms concerning for a right-sided colon cancer. Colonoscopy would locate a tumor and allow for biopsy. CBC and CEA may be needed as part of a preoperative and staging workup, but are not the next tests to perform. With visualized blood in the stool, there is no use in getting an FOBT, and a negative result could be falsely reassuring. CT colonoscopy might demonstrate a lesion in the colon but would not allow for a biopsy and would, therefore, be an extra, unnecessary test. For more information on this topic, please see the section on Clinical Presentation and Evaluation of Colon and Rectal Cancer.

5. Answer: D

Thrombosed external hemorrhoids can develop after vaginal delivery. This has been diagnosed in the first 48 hours, and the best treatment would be excision. NSAIDs and sitz baths can be used for symptom relief when diagnosis is made after 48 hours or after excision. Topical hydrocortisone has not been shown to provide any benefit for hemorrhoidal disease. Biopsy is indicated for lesions that are

suspicious for malignancy. Malignant lesions typically develop gradually, not acutely. For more information on this topic, please see the section on Treatment of Hemorrhoids.

Biliary Tract

O. Joe Hines, Meredith J. Sorensen, Uretz J. Oliphant, and Saad Shebrain

Diseases of the gallbladder and bile ducts are common in the adult population of North America. These conditions can be life threatening and may require a detailed understanding in order to effectively triage patients. Approximately 15% of adults have gallstones, and more than 800,000 cholecystectomies are performed annually in the United States, accounting for more than \$5 billion in health care costs. Accurate clinical assessment, including pertinent history and accurate physical examination, yields valuable information about the diagnosis of common diseases of the biliary tract. Laboratory tests are helpful in distinguishing among various causes of jaundice, and imaging studies play a pivotal role in confirming the diagnosis of biliary tract disease. To minimize the risk of iatrogenic injury, the surgeon must possess the skills to recognize common variations in the anatomy of the biliary tract and to perform careful dissection of the vital structures during surgery. This dictum was reemphasized in recent years with the meteoric rise in the popularity of laparoscopic cholecystectomy, which has replaced open cholecystectomy as the preferred operation for most patients with gallstone disease.

ANATOMY

The origin of the biliary tree is an outgrowth from the foregut. Three buds from this diverticulum become the liver, ventral pancreas, and gallbladder. Ultimately, the gallbladder is located in the right upper quadrant (RUQ) of the abdomen under the anatomic division of the right and left lobes of the liver. Normally, it is a thin-walled, contractile, pear-shaped organ measuring 10 × 5 cm and consists of the fundus, body, and neck, which narrows joining the cystic duct. The gallbladder contains approximately 50 mL of bile when distended and is mostly covered by peritoneum, whereas the remainder is attached to the liver.

The right and left hepatic ducts join to form the common hepatic duct, which is connected to the cystic duct to form the common bile duct (CBD). The cystic duct is lined by the spiral valves of Heister, which provide some resistance to bile flow from the gallbladder. In the hepatoduodenal ligament, the CBD lies to the right side of the patient, the proper hepatic artery to the left side, and the portal vein posterior to both of these. The right hepatic artery gives off the cystic artery before traversing into the right hepatic lobe. The cystic artery lies in the triangle of Calot, which is the anatomic area that is bound by the inferior margin of the liver superiorly, the common hepatic duct medially, and the cystic duct laterally. The CBD passes through the head of the pancreas, usually joins the pancreatic duct within 1 cm of the wall of the duodenum to form a

common channel, and then empties into the second portion of the duodenum through the ampulla of Vater. Bile flow into the duodenum is regulated in part by the sphincter of Oddi, which encircles this common channel. The most common anatomic configuration of this region is shown in Figure 16-1, which demonstrates the usual relations of the important ductal and arterial structures.

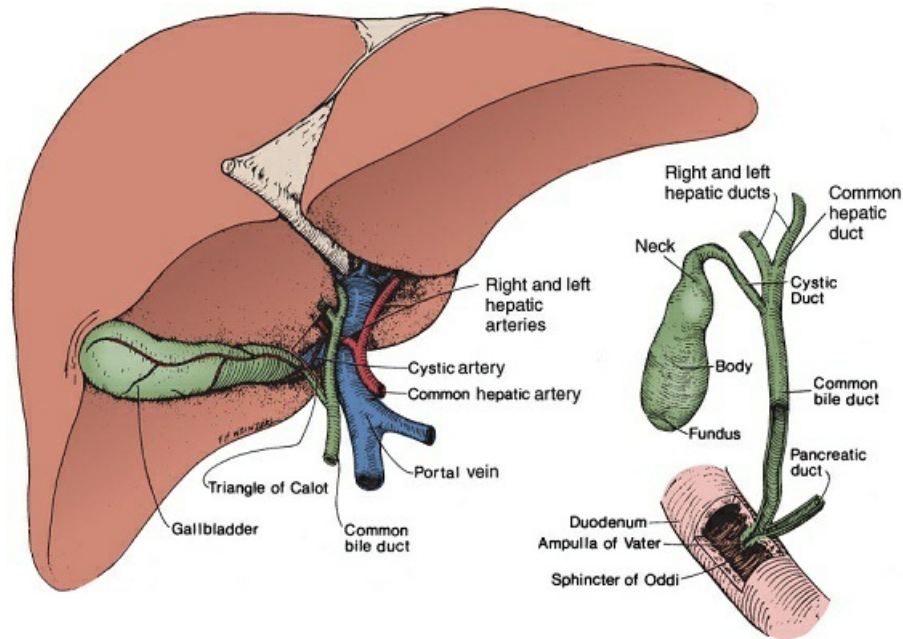

Figure 16-1 Anatomy of the gallbladder, porta hepatis, and extrahepatic bile ducts.

GALLSTONE DISEASE

Epidemiology of Gallstones

The incidence of gallstones increases with age, and women are affected approximately three times more often than men. The prevalence of gallstone disease among white women who are younger than 50 years of age is 5% to 15%; in older women, it is approximately 25%. Among white men who are younger than 50 years of age, the prevalence is 4% to 10%; in older men, it is 10% to 15%. Gallstone disease also tends to cluster in families. Native Americans have an extremely high prevalence of gallstones; more than 50% of men and 80% of women have mixed stones by 60 years of age. Obesity (excessive cholesterol biosynthesis), multiparity (altered steroid metabolism, lithogenic bile, gallbladder hypomotility), high-dose estrogen oral contraceptives, some cholesterol-lowering agents (alteration of cholesterol and bile acid biosynthesis), rapid weight loss (increased bile saturation index and gallbladder stasis), and prolonged total parenteral nutrition (hyperconcentration of bile and gallbladder stasis) all predispose to the formation of stones. Patients who have had rapid weight loss following bariatric surgery may form gallstones. Diseases that diminish the bile acid pool, like Crohn disease involving the terminal ileum or resection of the terminal ileum, increase the incidence of gallstones. Patients with hemolytic disorders and alcoholic cirrhosis tend to form pigment stones.

Patients may be able to prevent gallstone formation by avoiding obesity, following a high-fiber diet to diminish the enterohepatic circulation of dehydroxylated bile acids, eating meals at regular intervals to diminish gallbladder storage time, and eating foods with low levels of saturated fatty acids to diminish the

nucleation of lithogenic bile.

Pathogenesis of Gallstones (Cholelithiasis)

The most common type of gallstones in the Western population is mixed and contains a high proportion of cholesterol along with bile acids and lecithin. These stones account for approximately 75% of all types of gallstones. The relative concentrations of cholesterol, bile acids, and lecithin must remain within a limited range to maintain the cholesterol in solution. A change in their relative concentrations favors the formation and precipitation of cholesterol crystals. Precipitation of cholesterol as crystals tends to occur if the bile is lithogenic and supersaturated with cholesterol. These crystals, in the presence of enucleating factors, may agglomerate to form gallstones and entrap other components of bile, including bilirubin, mucus, and calcium, in the process. Most mixed stones do not contain enough calcium to make them radiopaque. Occasionally, a single large stone forms and is composed almost entirely of cholesterol (cholesterol solitaire).

Incomplete emptying of the gallbladder affords ideal conditions for agglomeration; for this reason, most stones form in the gallbladder rather than in the other parts of the biliary tree. The source of most stones found in the biliary ducts (choledocholithiasis) is the gallbladder. However, bile stasis and infection involving the bile ducts may predispose to the formation of primary bile duct calculi within the ducts, although this is uncommon.

Pigment stones are of two types, black and brown. Black pigment stones account for approximately 20% of all biliary stones and are generally found in the gallbladder. They typically form in sterile gallbladder bile and are commonly associated with hemolytic diseases and cirrhosis. In chronic hemolysis, there is hypersecretion of bilirubin conjugates in the bile and greater secretion of monoglucuronides compared with diglucuronides, which favors the precipitation of pigment stones. In contrast, brown stones are associated with infected bile. They are found primarily in the bile ducts and are soft. Pigment stones often contain enough calcium to render them radiopaque.

Gallbladder sludge is amorphous material that contains mucoprotein, cholesterol crystals, and calcium bilirubinate. It is often associated with prolonged total parenteral nutrition, starvation, or rapid weight loss. Gallbladder sludge may be a precursor of gallstones.

Diagnostic Evaluation

History and Physical Examination

The identification of biliary tract disease requires a focused history and careful physical examination. Narrowing the differential diagnosis and determining the cause of the biliary tract disease can be accomplished by gathering valuable clues that point to either an acute or a chronic condition. If the patient is jaundiced, the history can suggest either obstructive or hepatocellular disease and may indicate an underlying malignancy. Specific physical findings may also yield useful information that can help with the evaluation.

The hallmark of gallstone disease is pain referred to as biliary colic. The pain is usually steady, fairly severe, and located in the RUQ or, less commonly, in the epigastrium of the abdomen, sometimes passing through to the back at the same level. The pain is visceral, often described as dull or aching, and may last from 1 to 4 hours. The pain is thought to be secondary to increased pressure in the gallbladder that results from contraction against a stone that is impacted in the cystic duct. Typical biliary colic is caused by obstruction

and is not associated with acute inflammation or infection. The pain tends to occur postprandially, possibly after a large or fatty meal, but it may have no relation to meals and awaken the patient at night. The patient may seek urgent evaluation in an emergency room in order to address the pain. Nausea and vomiting may accompany biliary colic. The pain is seldom relieved by anything but time and potent analgesics. The patient is most commonly well before the onset of pain and then again within minutes to a few hours after the pain subsides.

Acute cholecystitis is the acute inflammation and infection of the gallbladder. These patients experience tenderness that is steady or increasing in nature and is localized to the RUQ of the abdomen or in the epigastrium. The pain lasts longer than 3 to 4 hours and may continue for several days. It is mediated by somatic sensory nerves because the parietal peritoneum is usually irritated. It may be accompanied by nausea, vomiting, and systemic manifestations of an inflammatory process including fever, tachycardia, and, in more severe cases, hemodynamic instability.

In patients with jaundice, the presence of light-colored stools and dark, tea-colored urine suggests extrahepatic biliary obstruction. Patients with malignancies (e.g., carcinoma of the pancreas) generally have dull, vague, or insignificant upper abdominal pain. A history of marked weight loss is often present in patients with malignant conditions. Pruritus is believed to be caused by high tissue concentrations of reabsorbed conjugated bile acids and is often present in patients with obstructive jaundice.

On physical examination, a patient with biliary colic usually appears uncomfortable and restless, whereas a patient who has pain associated with inflammation and acute cholecystitis tends to be still because the pain is aggravated by movement. The pulse rate may be high secondary to pain, inflammation, or infection. Fever often accompanies acute cholecystitis but not biliary colic, and high fever may be present with gangrene of the gallbladder or if the patient has cholangitis. Low blood pressure signifies severe dehydration or septic shock. The abdomen of patients with biliary colic is soft, but some tenderness may be found in the RUQ. Once the pain subsides, the abdomen is nontender between episodes of colic. In acute cholecystitis, examination of the abdomen may show a positive Murphy sign. A Murphy sign is the cessation of inspiration because of pain on deep palpitation of the RUQ when the visceral peritoneum overlying the gallbladder is inflamed. Once the inflammation spreads to the adjacent parietal peritoneum, abdominal examination shows localized guarding and may demonstrate rebound tenderness. A tender mass representing the inflamed gallbladder may also be palpable in the RUQ of the abdomen in acute cholecystitis. The presence of a nontender, palpable gallbladder with jaundice suggests underlying malignant disease, such as carcinoma of the pancreas and is known as Courvoisier sign (see Chapter 17, Pancreas). In the presence of a malignant obstruction of the CBD, the gallbladder is passively distended as a result of back pressure and is palpable in the RUQ. If a stone is the cause of the distal ductal obstruction, the site of origin of the stone is generally a diseased thick-walled gallbladder, which is incapable of passive distension.

Laboratory Tests

A number of laboratory tests aid in the diagnosis and management of biliary tract disease. Liver function tests are helpful in detecting hyperbilirubinemia and providing information about the underlying disease process. The serum level of unconjugated (indirect) bilirubin increases in hemolytic disorders, whereas the conjugated (direct) fraction is elevated with extrahepatic biliary obstruction or cholestasis. Alkaline phosphatase (ALP) is

synthesized by the biliary tract epithelium. Serum ALP levels increase as a result of overproduction in conditions that cause extrahepatic biliary obstruction or, less commonly, from cholestasis resulting from a drug reaction or primary biliary cirrhosis. The serum level of this enzyme is moderately elevated in hepatitis, and it may also be elevated as a result of bone disease. The ALP of hepatobiliary origin may be differentiated from that originating from bone by confirming its heat stability. The concomitant elevation of γ -glutamyl transferase (GGT) also indicates that the source of the elevated ALP is the biliary tract. Aspartate aminotransferase (AST) and alanine aminotransferase (ALT) are released from hepatocytes, and serum levels of both enzymes are increased significantly in various types of hepatitis. AST and ALT are also often elevated with biliary obstruction, particularly when it is acute. As a rule, however, the increase in ALP and GGT is greater than the increase in the levels of AST and ALT in biliary obstruction. The converse suggests hepatitis. If the biliary ductal system is partially obstructed (e.g., by a primary or metastatic neoplasm), ALP is released into the serum from the obstructed ducts, but the serum bilirubin may be normal. The international normalized ratio is often elevated (prothrombin time is often prolonged) in patients with obstructive jaundice as a result of the malabsorption of vitamin K. In obstructive jaundice, the water-soluble conjugated (direct) bilirubin is excreted in the urine. On the other hand, urobilinogen is produced in the intestine as a result of bacterial metabolism of bilirubin. Then it is reabsorbed from the intestine and secreted in the urine. Bile duct obstruction leads to the reduction of urobilinogen in the urine because the excretion of bilirubin into the intestine is blocked.

The hemoglobin or hematocrit may be elevated if the patient is dehydrated. Leukocytosis with a shift to the left suggests acute inflammation and infection. Serum amylase and lipase may be slightly elevated in both acute cholecystitis and acute cholangitis, but marked elevations suggest acute pancreatitis.

Imaging Studies

Imaging studies are very helpful in establishing the definitive diagnosis in patients who have clinical features that suggest biliary disease. They are also useful in a variety of therapeutic interventions.

The initial study of choice for patients with biliary disease is ultrasonography. The study is noninvasive, quick, and relatively inexpensive, and does not entail the use of radiation. Ultrasonography has replaced the oral cholecystogram for routine workup of patients with biliary colic. For stones in the gallbladder, both the sensitivity and the specificity of this study are approximately 95%. Ultrasonography can successfully detect stones as small as 3 mm in diameter, and sometimes smaller stones and debris like gallbladder sludge may be seen (Figure 16-2). Ultrasonography is highly sensitive for detecting dilation of the bile ducts and may provide information on whether the site of biliary obstruction is intrahepatic or extrahepatic. The bile duct is generally considered dilated if it is larger than 7 mm. However, the ultrasound is less helpful for visualizing stones in the bile ducts because of the overlying structures like the duodenum, which can contain air. If the gallbladder is distended and the ducts are dilated, the site of obstruction is likely to be distal to the junction of the cystic duct and the common hepatic duct. The finding of a thickened gallbladder wall or pericholecystic fluid supports the diagnosis of acute cholecystitis. Additionally, ultrasonography provides information about the liver and pancreas.

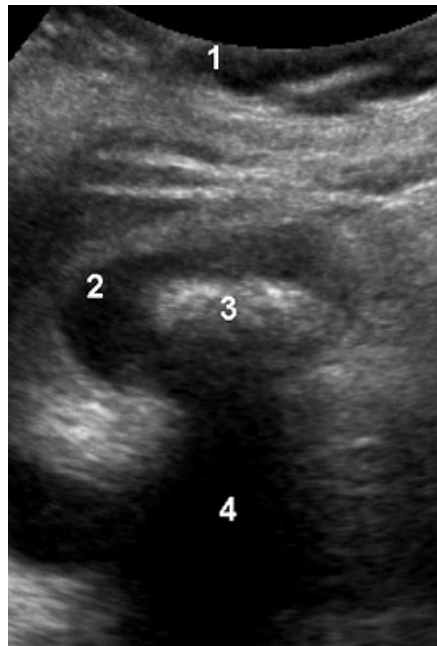

Figure 16-2 Ultrasound of the gallbladder showing gallstones. (1) Anterior abdominal wall; (2) gallbladder; (3) stones; (4) acoustic shadow.

Rarely, gallstones are visible utilizing plain radiographs. Approximately 10% to 15% of gallstones contain sufficient calcium to render them radiopaque. Other findings on a plain x-ray include air in the biliary tree that is present as a result of communication between the biliary and gastrointestinal (GI) tracts secondary to a pathologic fistula or a connection created by a previous procedure. Also, air in the lumen or wall of the gallbladder may be seen in acute emphysematous cholecystitis.

Computed tomography (CT) is not the preferred test for the diagnosis of cholelithiasis because of the lower sensitivity in detecting gallstones, the higher cost compared with ultrasonography, and the risks of radiation. CT scan may be useful to assess patients with severe acute biliary disease, to rule out other causes of biliary obstruction, or to identify an alternate diagnosis. Recently, the advent of CT cholangiography has been shown to reliably display anatomic detail of the biliary tree. For some patients CT scan can be used to guide percutaneous needle aspiration for Gram stain, cytology, or core needle biopsy for histology to establish a definitive diagnosis.

Magnetic resonance cholangiography (MRC) refers to selected MR imaging of the biliary and pancreatic ducts, which is helpful in demonstrating common duct stones and other-biliary tract abnormalities. It is commonly utilized as a first test now before percutaneous transhepatic cholangiogram (PTC) or an endoscopic retrograde cholangiopancreatogram (ERCP). An MRC may be all that is needed, but it usually provides preliminary data before a more invasive imaging test. The obvious advantages of this diagnostic procedure are that it is noninvasive and it does not involve the use of radiation.

Radionuclide biliary scanning (hepatobiliary iminodiacetic acid [HIDA] scan) involves the intravenous injection of a 99m technetium-labeled derivative of iminodiacetic acid. The radionuclide is excreted by the liver into the bile in high concentrations. Then it enters the gallbladder (if the cystic duct is patent) and duodenum. The normal gallbladder begins to fill within 30 minutes. Visualization of the CBD and duodenum without filling of the gallbladder after 4 hours indicates cystic duct obstruction, which supports the diagnosis of acute

cholecystitis. The sensitivity and specificity of the HIDA scan for diagnosing acute cholecystitis are 95% to 97% and 90% to 97%, respectively. False-positive results may occur in patients who are receiving total parenteral nutrition or those who have hepatitis. The scan is also of value in identifying a suspected bile leak after surgery, but it is rarely used for this now. The HIDA scan is not useful for showing stones in either the gallbladder or the CBD.

In patients with obstructive jaundice with evidence of extrahepatic obstruction on ultrasonography, detailed radiographic visualization of the biliary ductal anatomy may be helpful in confirming the diagnosis and planning therapy. Direct injection of contrast agent into the ducts is necessary in these cases. This may be achieved by performing a PTC or ERCP. PTC involves inserting a thin needle through the skin and body wall, into the liver parenchyma, and injecting contrast medium directly into the intrahepatic bile ducts. Dilated bile ducts facilitate this procedure, yielding a success rate of more than 95%. If the ducts are of normal caliber, the test is successful only 70% to 80% of the time. PTC is particularly valuable for visualizing the proximal ductal system. It can also be used to obtain a cytologic diagnosis, extract stones, and aid in the placement of a biliary drainage catheter into the obstructed bile ducts. ERCP requires a skilled endoscopist, who cannulates the sphincter of Oddi and injects contrast medium to obtain a picture of the biliary and pancreatic ductal anatomy. In addition, ERCP can be used to perform a sphincterotomy, which involves cutting the sphincter of Oddi with an electrosurgical current through a wire attached to the ERCP catheter. This facilitates the extraction of biliary calculi and placing a stent through an area of bile duct obstruction. If coagulopathy is present, it must be corrected before either PTC or ERCP.

Figure 16-3 shows an algorithm for the evaluation of a jaundiced patient.

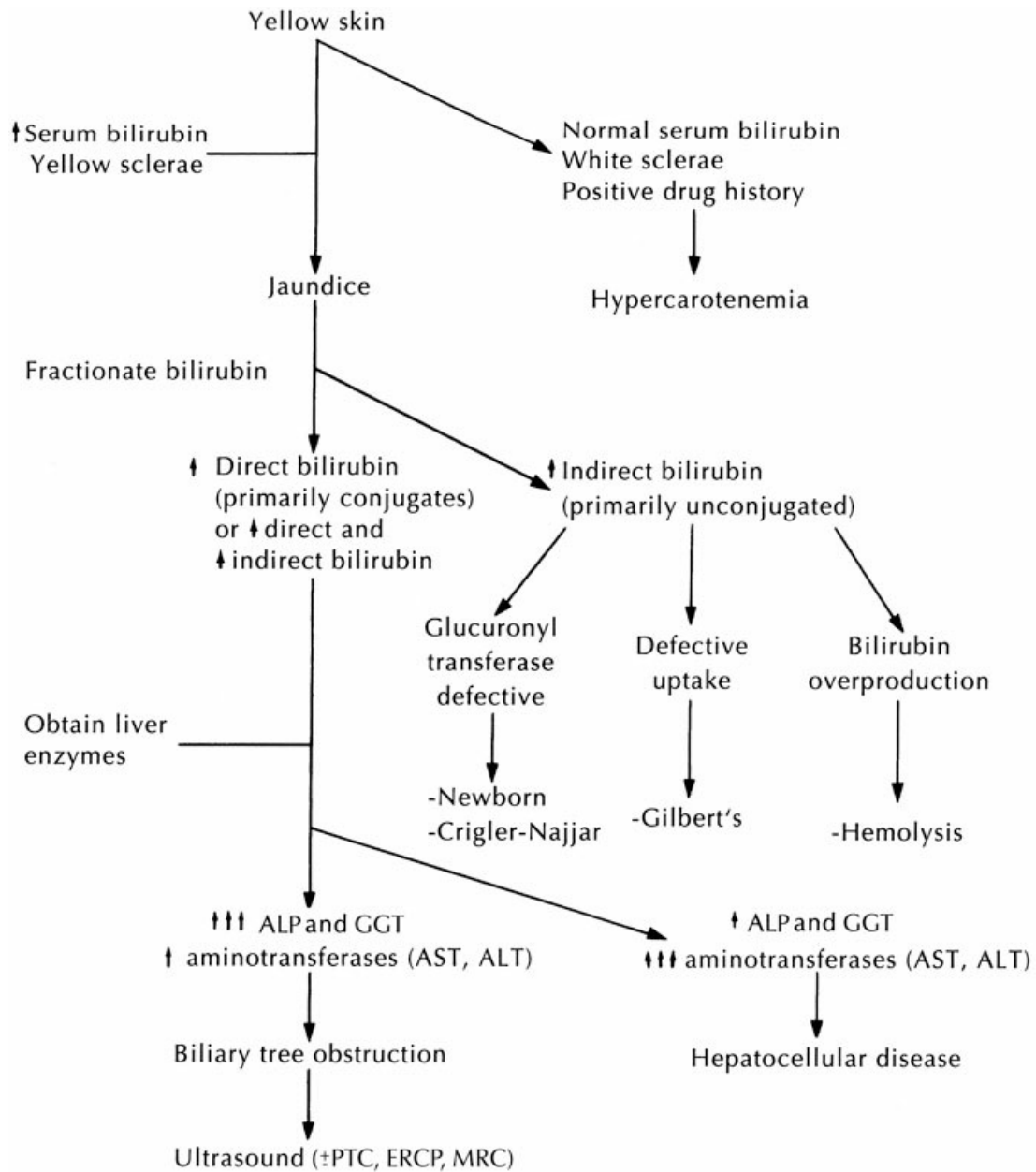

Figure 16-3 Algorithm for the evaluation of a jaundiced patient. ALP, alkaline phosphatase; ERCP, endoscopic retrograde cholangiopancreatogram; GGT, γ -glutamyl transferase; MRC, magnetic resonance cholangiography; PTC, percutaneous transhepatic cholangiogram.

Clinical Presentation and Treatment of Gallstone Disease

Asymptomatic Gallstones

The majority of patients with gallstones will remain asymptomatic. Of these individuals, approximately 1% to 2% per year will develop symptoms or complications of gallstone disease. Thus, two-thirds of individuals remain free of symptoms or complications after 20 years. Although complications secondary to gallstones may occur at any time, most patients experience symptoms for some time before a complication develops. Thus, in adults, prophylactic cholecystectomy is not indicated for asymptomatic gallstones. However, after patients have symptoms of biliary colic, they are at increased risk for complications and should consider elective

cholecystectomy. The risk of gallbladder carcinoma in patients with gallstones is too low to justify cholecystectomy for asymptomatic gallstones. There is a higher risk in patients with so-called porcelain gallbladder caused by calcification of the gallbladder wall. The risk has been noted to be lower in recent series.

Acute Cholecystitis

The underlying pathology in acute cholecystitis is similar to that of biliary colic, except that there is sustained obstruction of the cystic duct in this condition and it is associated with inflammation and infection. The inflammation extends beyond the visceral peritoneum overlying the gallbladder to involve the parietal peritoneum. Left untreated, complications of empyema, gangrene, or perforation of the gallbladder may result from progression of the disease process. Most patients with acute cholecystitis have a history of biliary colic, dyspepsia, or fatty food intolerance. The pain of acute cholecystitis is constant. It is located in the RUQ of the abdomen or the epigastrium and may radiate to the back, shoulder, or scapula. Nausea and vomiting are common. The patient is usually febrile, and on examination, the patient has tenderness in the RUQ and a positive Murphy sign. Once inflammation progresses to involve the parietal peritoneum, the patient has rebound tenderness and guarding. A tender mass is palpable in the RUQ in approximately 20% of cases. Rarely, generalized peritonitis with rebound tenderness may be present if the disease has progressed to free perforation.

The differential diagnosis is long but should include acute hepatitis, acute pancreatitis, perforated peptic ulcer, and acute appendicitis. A careful history, physical, and diagnostic evaluation will lead to an accurate diagnosis in most patients. Laboratory studies demonstrate a leukocytosis and a left shift. Mild increases in AST, ALT, and ALP are common. Patients may have a mild hyperbilirubinemia (mostly direct), but a significant elevation in the serum bilirubin suggests a CBD stone. On occasion, the patient will demonstrate a slight elevation of the serum amylase.

Ultrasonography is very helpful in making a definitive diagnosis. In addition to detecting gallstones with a high degree of accuracy, the study often shows specific characteristic findings of acute cholecystitis, such as a distended gallbladder, thickened gallbladder wall (>3 to 4 mm), pericholecystic fluid collection, and ultrasonographic Murphy sign. This sign is elicited by demonstrating the presence of the most tender spot directly over the sonographically localized gallbladder with the ultrasound probe. This sign is present in 98% of patients with acute cholecystitis. Ultrasonography can also provide additional information about the liver, intrahepatic bile ducts, CBD, and pancreas.

If there is any suspicion of an intestinal perforation, that is, peptic ulcer perforation, plain radiographs of the chest and abdomen should be obtained. Upright views are necessary to exclude pneumoperitoneum from another underlying cause of the acute abdomen. Plain x-rays may also show gallstones if they are radiopaque. However, the finding of stones does not in and of itself establish the diagnosis of acute cholecystitis. Sometimes the patient will undergo evaluation for abdominal complaints by CT scan in equivocal cases. The CT can show gallbladder wall thickening and pericholecystic stranding (Figure 16-4), but this imaging test can sometimes miss subtle inflammation of the gallbladder and may miss small stones.



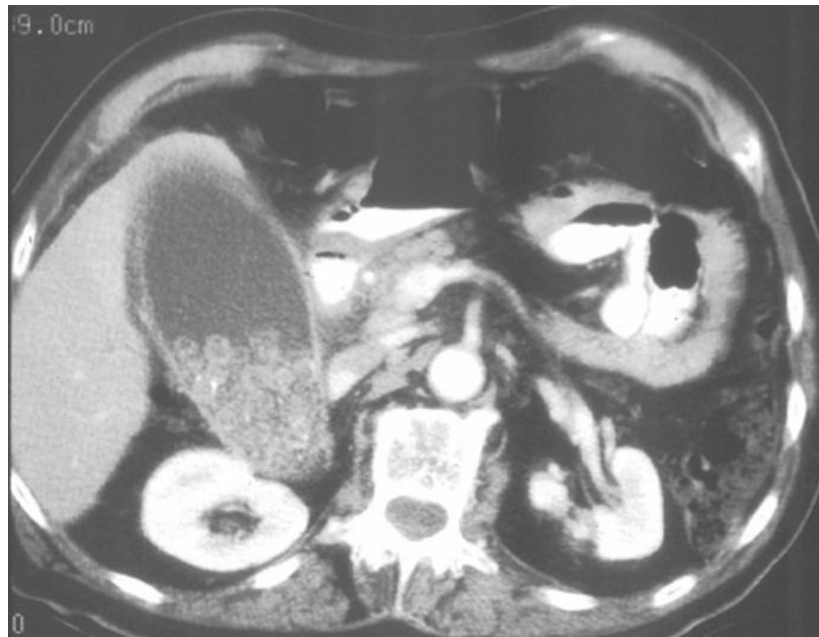

Figure 16-4 Computed tomography scan of a patient with acute cholecystitis. The gallbladder contains multiple gallstones, has a thick wall, and is surrounded by stranding and edema.

A HIDA scan is rarely utilized to establish the diagnosis of acute cholecystitis, but it may be useful in confirming the diagnosis in cases with a strong clinical suspicion of this diagnosis with ultrasonographic evidence to support the diagnosis. Nonvisualization of the gallbladder after 4 hours of the study indicates cystic duct obstruction and is interpreted as positive for acute cholecystitis. However, certain patients (e.g., individuals receiving total parenteral nutrition, those who have fasted for a long time or who are on narcotics such as morphine, which may cause spasm of the sphincter of Oddi) may demonstrate nonvisualization of the gallbladder on HIDA scan, yielding a false-positive result.

The initial management of acute cholecystitis includes withholding oral intake, administering intravenous fluids, and starting antibiotic therapy. The bacteria commonly associated with acute cholecystitis are *Escherichia coli*, *Klebsiella pneumoniae*, and *Streptococcus faecalis*. Most cases, therefore, can be covered with antibiotics that address Gram-negative aerobes and enterococcus. Parenteral analgesics may be administered judiciously after the diagnosis is confirmed and further plans for therapy are made. A nasogastric tube is rarely required but is recommended when vomiting occurs.

Most patients are best served by early cholecystectomy within a few days of presenting. Once the patient has benefited from some hydration and antibiotic treatment, surgery is indicated. This approach prevents the potential complications of gangrene, perforation, and sepsis, and makes the surgical procedure easier than if it were performed later in the course of the disease, when the inflammatory reaction is more severe. However, the procedure should be delayed if major medical problems must be addressed, and performed earlier if perforation or abscess is suspected. The cholecystectomy may be performed laparoscopically but may require an open procedure if bleeding or poor definition of the anatomy leads to technical difficulty. As with all urgent or emergent operations, surgery for acute cholecystitis is associated with slightly higher mortality and morbidity rates compared with those for elective cholecystectomy, often as a result of underlying cardiovascular, pulmonary, or metabolic disease.

Patients with acute cholecystitis who are too ill to undergo cholecystectomy may require cholecystostomy. This procedure involves the percutaneous placement of a tube under ultrasound guidance through the liver into the gallbladder. This allows for the decompression of the gallbladder by draining the contents of the gallbladder. It is an effective approach for patients who are poor candidates for surgical management.

Acute gangrenous cholecystitis is associated with a morbidity rate of 15% to 25% and a mortality rate of 20% to 25%. Patients with this condition tend to be older and generally have more serious comorbid conditions than patients with simple acute cholecystitis. Often, these patients will present with a more serious systematic illness with a higher leukocytosis. Treatment includes stabilization of the medical condition, administration of broad-spectrum antibiotics, and performance of emergency cholecystostomy or cholecystectomy depending on the patient's ability to tolerate surgery.

Acute emphysematous cholecystitis results from gas-forming bacteria and is associated with a higher risk of gangrene and perforation compared with nonemphysematous cholecystitis. It generally affects older individuals, and diabetes mellitus is present in 20% to 50% of these patients. The classic findings on plain radiographs include air within the wall or lumen of the gallbladder, an air-fluid level within the lumen of the gallbladder, or air in the pericholecystic tissues. Air in the bile ducts may also be seen. Patients with acute emphysematous cholecystitis should receive broad-spectrum antibiotics, including coverage for anaerobes. In addition, they should undergo emergency cholecystectomy.

Although most patients with acute cholecystitis have associated calculi, acute cholecystitis can occur without calculi. Acute acalculous cholecystitis may complicate the course of a patient who is being treated for other conditions in a medical or surgical intensive care unit. Many patients are receiving total parenteral nutrition and mechanical ventilatory support and are immunosuppressed. Establishing the diagnosis of acute acalculous cholecystitis can present significant difficulty. The clinical features resemble those of acute calculous cholecystitis; however, the patient often cannot give a coherent history, and the associated conditions result in complex physical findings that are less revealing and more difficult to interpret. Ultrasonography or CT scan is helpful in establishing the diagnosis. Ultrasonography may show gallbladder distension, a thickened gallbladder wall, pericholecystic fluid, and a sonographic Murphy sign if the patient is responsive. A HIDA scan may help establish the diagnosis, but it often yields a false-positive result and is associated with a specificity of only 38% in such cases. After the diagnosis is established, the management is similar to that of patients with acute calculous cholecystitis.

Chronic Cholecystitis

Chronic cholecystitis is the most common form of symptomatic cholelithiasis. It results from repeated minor episodes of cystic duct obstruction with subsequent inflammation and fibrosis of the gallbladder wall. Clinically, biliary colic is the most common symptom associated with chronic calculous cholecystitis. The pain is colicky and located in the RUQ and epigastric area. The pain comes in mild to moderate or even severe attacks, usually within hours of eating, and lasts 30 minutes to several hours. Nausea and vomiting may accompany the pain. Because the condition is not associated with acute infection, fever and chills are absent. Other associated symptoms include intolerance to fatty foods, flatulence, belching, and indigestion. These symptoms are encompassed by the collective term *dyspepsia*. However, the symptoms of dyspepsia are nonspecific and may be secondary to other diseases. Physical examination may demonstrate mild RUQ

tenderness, especially during the attacks, but there may be no overt signs of peritoneal irritation. Between episodes of biliary colic, the abdomen shows no specific abnormality. Jaundice is not caused by cystic duct obstruction, and if present, other causes such as CBD stone, should be excluded. The differential diagnosis includes peptic ulcer disease, gastroesophageal reflux, ureteral obstruction, irritable bowel syndrome, and angina pectoris, among others.

Laboratory tests including the total and differential leukocyte counts and liver function tests may be entirely normal. Typically, biliary colic is distinguished from acute cholecystitis by the presence of the characteristic clinical features described previously and by the absence of leukocytosis. Ultrasonography is the initial test of choice and can confirm the presence of gallstones in more than 95% of cases.

Initial management of biliary colic includes pain control and observation. Elective laparoscopic cholecystectomy is indicated in most patients with symptomatic cholelithiasis. In patients with a history of multiple abdominal surgeries, an open cholecystectomy is an option. In selected patients, intraoperative cholangiogram (IOC) is performed to evaluate the biliary ducts for stones and to delineate anatomy. When stones are identified in the CBD, the duct should be explored at the time of surgery, or postoperatively via ERCP and sphincterotomy to extract the stones.

Nonoperative management of symptomatic gallstones is rarely used because of the safety, efficacy, and availability of laparoscopic cholecystectomy. Dissolution therapy is an option in 15% of patients with cholelithiasis who are poor operative candidates and in those who refuse surgery. Unfortunately, this approach is not effective. Options include dissolution with or without extracorporeal shock wave lithotripsy (ESWL). Ursodeoxycholic acid is the most commonly administered agent. It reduces the cholesterol saturation of bile by inhibiting cholesterol secretion. The resulting undersaturated bile dissolves the solid cholesterol in the gallstones. It is taken for at least 6 months and is more likely for a year. This therapy yields a dissolution rate of 90% for stones smaller than 5 mm and 60% for calculi smaller than 10 mm. However, there is a 50% recurrence of gallstones within 5 years of discontinuing the therapy. ESWL has been used in the past to manage gallstone disease in selected patients, but support for this procedure has waned, because these patients are at an increased risk for postprocedural pancreatitis and may form new stones following the procedure.

Choledocholithiasis and Acute Cholangitis

Stones in the CBD or choledocholithiasis can be either primary or secondary. Primary stones are very rare and develop *de novo* within CBD. Secondary stones are the most common and originate from the gallbladder and pass through the cystic duct to enter the CBD. Although the smaller stones that enter the CBD can progress further into the duodenum, choledocholithiasis may lead to biliary colic, obstruction, cholangitis, or pancreatitis.

Clinically, approximately 50% of patients with choledocholithiasis may remain asymptomatic. However, patients may present with biliary colic, obstructive jaundice, cholangitis, and pancreatitis. Biliary colic was described above. The jaundice (light-colored stools and dark, tea-colored urine) associated with choledocholithiasis may fluctuate in intensity compared with the progressive jaundice caused by malignant disease. In the presence of concomitant infection, usually with *E. coli* or *K. pneumoniae*, acute cholangitis will develop. It is characterized by jaundice, RUQ abdominal pain, and fever associated with chills (Charcot triad). A patient with severe acute suppurative cholangitis may develop septic shock. In this condition, the patient

may be hypotensive and demonstrate mental confusion in addition to Charcot triad. These five features together constitute Reynold pentad. Acute cholecystitis is differentiated from acute cholangitis by the lack of biliary obstruction and jaundice. Abdominal examination may be unremarkable in a patient with choledocholithiasis or may reveal tenderness in the RUQ if cholangitis is present. Rebound tenderness is not usually found, even in the presence of acute cholangitis. Other than choledocholithiasis, obstructive jaundice or cholangitis can be caused by periampullary malignancy and stricture, most commonly iatrogenic after cholecystectomy or secondary to chronic pancreatitis. Mirizzi syndrome, a condition in which a large stone in the gallbladder compresses the common hepatic duct, can also lead to obstructive jaundice.

The diagnostic evaluation of jaundice associated with probable choledocholithiasis starts with laboratory studies described previously. In patients with cholangitis, the leukocyte count is usually elevated. Bile duct obstruction, partial or total, leads to elevation in total bilirubin, with a predominance of the direct fraction, marked elevation of serum ALP and GGT, and mild elevations of AST and ALT. Serum amylase and lipase may be elevated in cases of pancreatic duct obstruction. Ultrasonography is the best initial imaging study in patients with choledocholithiasis and cholangitis. It often shows dilated intrahepatic and extrahepatic ducts along with the presence of gallbladder stones, suggesting that stones are the likely cause of the common duct obstruction. As stated previously, stones in the CBD are frequently missed on ultrasonography. Magnetic resonance cholangiopancreatography (MRCP), ERCP, or PTC are the best studies to define the specific site and determine the source of the bile duct obstruction. The advantage of ERCP is that not only can the diagnosis be established, but the stones can also be extracted. Figure 16-5 shows an MRCP with a stone in the distal CBD.

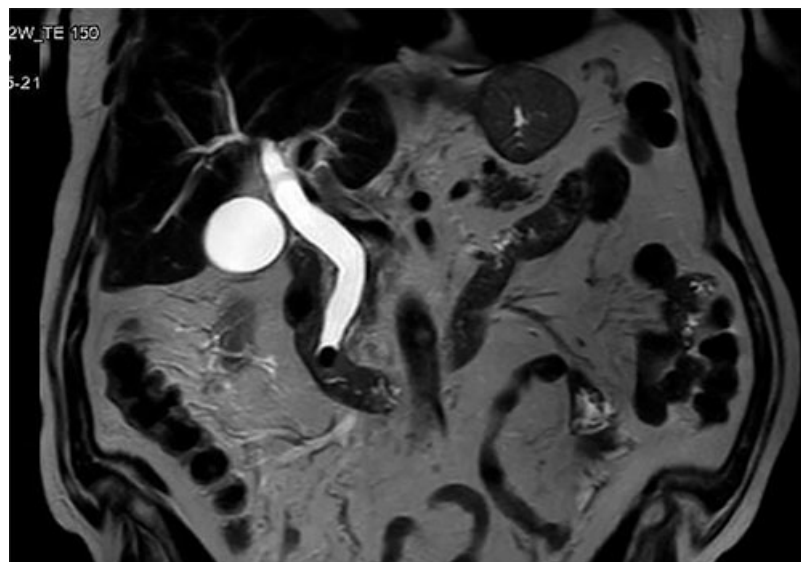

Figure 16-5 Magnetic resonance cholangiopancreatogram illustrating the common bile duct with a stone impacted distally.

The management of **choledocholithiasis** depends on available experience and the clinical situation. A patient with choledocholithiasis without evidence of cholangitis should undergo laparoscopic cholecystectomy and IOC, possibly followed by laparoscopic CBD exploration if stones are seen. If the bile duct cannot be cleared of stones by laparoscopic exploration, open bile duct exploration or postoperative ERCP and

sphincterotomy may be required. **Acute suppurative cholangitis** is a potential life-threatening condition and requires *urgent intervention*. Initial management includes resuscitation with intravenous fluids and antibiotics. The patient should be monitored closely in an intensive care unit. Blood cultures are obtained, and broad-spectrum antibiotics targeting Gram-negative rods should be initiated. Any clotting abnormalities should be corrected by giving parenteral vitamin K or administering fresh frozen plasma before an invasive procedure. More than 70% of patients with cholangitis respond to this treatment algorithm, especially if the CBD stone passed to the duodenum. When the patient has recovered from the acute episode, a cholecystectomy should be performed. Patients who do not respond to the initial therapy should have an urgent biliary decompression through ERCP, percutaneous transhepatic tube placement, or open surgery.

The success rate with ERCP and sphincterotomy in removing stones from the CBD is >90%, with a complication rate of approximately 5% to 10% (e.g., pancreatitis, duodenal perforation, and bleeding). Endoscopic intraluminal lithotripsy can be used to break up large stones. The fragments can then pass spontaneously or be removed with ERCP and sphincterotomy. If the stones cannot be removed by these methods, an open procedure is necessary.

Acute Biliary (Gallstone) Pancreatitis

Pancreatitis is commonly caused by gallstones (40% of cases, more in women) and alcohol (40%, more in men). When caused by gallstones, it is called gallstone or biliary pancreatitis. This occurs because of transient or persistent obstruction of the pancreatitis duct, usually at the ampulla of Vater, by a large stone or the passage of small stones and biliary sludge. Patients with acute pancreatitis present with acute upper abdominal pain, often radiating to the back with tenderness usually in the upper abdomen. Severe cases may present with peritoneal signs, simulating other causes of an acute abdomen. Nausea, vomiting, and a low-grade fever are frequent, as are tachycardia and hypotension secondary to hypovolemia. Severity of acute pancreatitis can be predicted on the basis of clinical, laboratory, and radiologic risk factors. Some of these can be performed on admission to assist in a triage of patients (e.g., Ranson criteria), whereas others can be obtained only after the first 48 to 72 hours or later. Management of patients with acute biliary pancreatitis includes initial resuscitation and supportive care, with correction of fluid deficits and electrolyte derangements. Once the acute episode of pancreatitis has resolved, the gallbladder should be removed as expeditiously as possible to avoid recurrent pancreatitis. If the pancreatitis is mild to moderate in severity, a laparoscopic cholecystectomy can be performed safely, often within the first 48 to 72 hours of admission. By this time, the abdominal pain has largely resolved and the serum amylase level is returning to normal. Without a cholecystectomy, as many as 60% of patients will experience recurrent gallstone pancreatitis within 6 months. A longer delay may be justified in patients who have had severe pancreatitis and in whom local inflammation or systemic illness contraindicates surgery. In these cases, ERCP with endoscopic sphincterotomy may reduce the incidence of recurrent pancreatitis to between 2% and 5% over 2 years. An IOC should always be performed at the time of the cholecystectomy to confirm that the bile duct is free of stones.

Antibiotics are added for severe pancreatitis and for the management of septic complications. If acute cholecystitis was present, an interval cholecystostomy may be required. Emergent ES with stone extraction may be lifesaving in some patients with severe biliary pancreatitis. It should be used when a patient with pancreatitis is known to have gallstones, when a high suspicion of choledocholithiasis is present, and when the

clinical course does not improve within 24 to 36 hours with normal resuscitative efforts.

Gallstone Ileus

Gallstone ileus (mechanical bowel obstruction caused by a gallstone) accounts for <1% of all cases of intestinal obstruction. It is an uncommon complication that results from a gallstone eroding through the wall of the gallbladder into the adjacent bowel (usually duodenum), creating a cholecystoenteric fistula. The stone migrates until it lodges in the narrowest portion of the small bowel, just proximal to the ileocecal valve. Patients present with symptoms of bowel obstruction and air in the biliary tree.

It occurs more commonly in women than in men (3.5:1 ratio). A history of biliary colic or gallstone disease is common. Patients present with the clinical picture (symptoms and signs) of small intestinal obstruction including nausea, vomiting, abdominal pain, and distension. Occasionally, the intermittent nature of the obstruction in the early stages (before impaction of the stone) often results in delay in the diagnosis.

Plain radiographs of the abdomen show findings of small intestinal obstruction and may show air in the biliary tree. Occasionally, a large stone has sufficient calcium to be seen in the intestine. Ultrasonography is useful in documenting gallstones. CT with oral contrast is the preferred diagnostic test, because it can demonstrate air in the biliary tree, a biliary-enteric fistula, the site of obstruction, and the obstructing stone. The CT scan in Figure 16-6 shows a stone in distal small bowel, with proximal bowel distension, distal bowel collapse, and gas in the gallbladder.

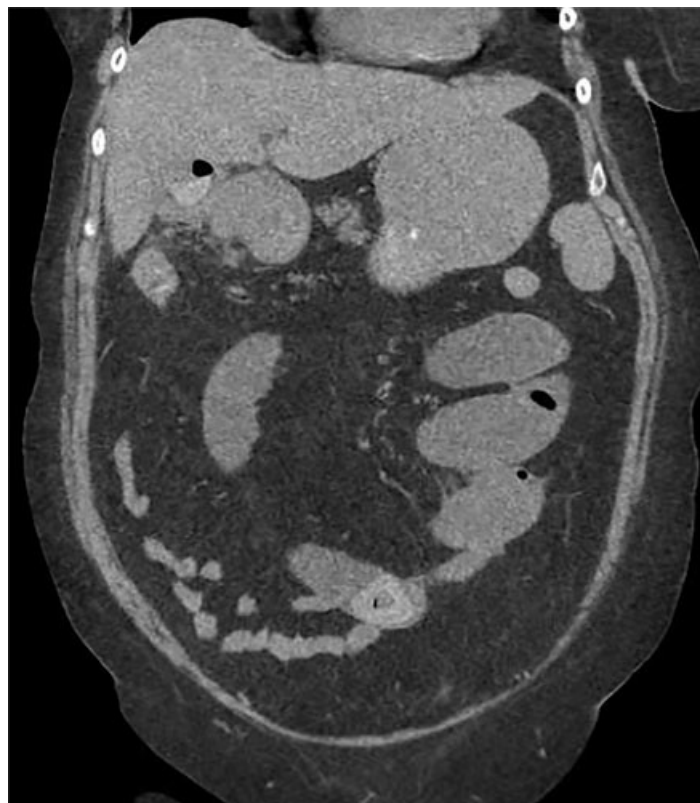

Figure 16-6 This computed tomography scan shows a stone in the distal small bowel, with proximal bowel distension, distal bowel collapse, and gas in the gallbladder.

Gallstone ileus is managed initially as a small bowel obstruction, and this includes the placement of a

nasogastric tube for decompression of the obstruction and intravenous hydration. This should be followed by exploratory laparotomy (or laparoscopy) and removal of the obstructing gallstone by milking it back to an enterotomy made in healthy intestine Figure 16-7. The entire bowel should be searched diligently for other stones. Many of these patients are elderly and will not tolerate prolonged operations, but in a few select patients who are otherwise healthy, cholecystectomy and definitive correction of the internal fistula may also be performed.



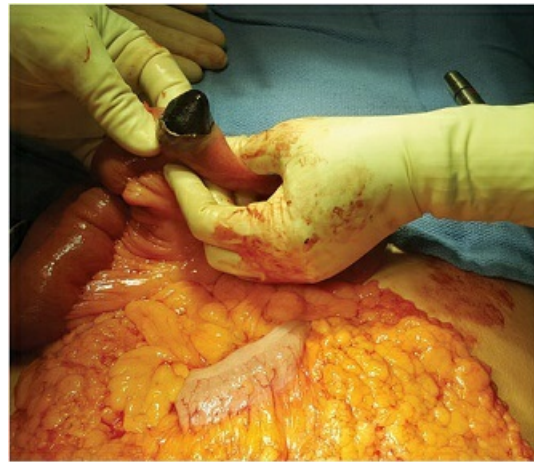

A



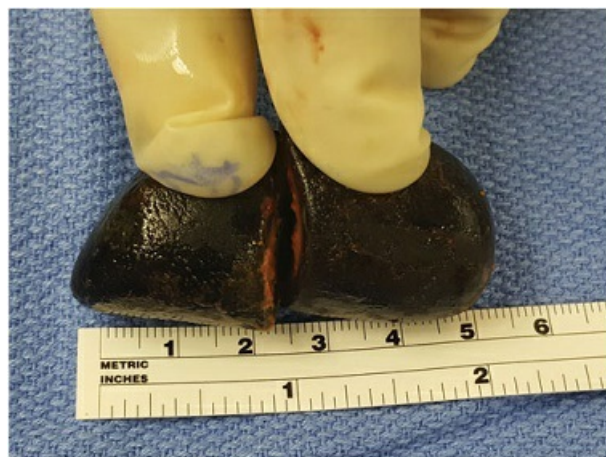

B

Figure 16-7 Gallstone ileus. A, Intraoperative photo of a gallstone in the small intestine causing an obstruction. B, The gallstone after removal.

Table 16-1 summarizes the common clinical syndromes and complications that can result from cholelithiasis.

TABLE 16-1 Summary of the Common Clinical Syndromes That Result from Cholelithiasis and the Complications of Cholelithiasis

Syndrome	Etiology	Findings
Biliary colic	Transient cystic duct obstruction	Episodes of upper abdominal pain Nonspecific physical findings

		Ultrasound: cholelithiasis
Acute cholecystitis	Sustained cystic duct obstruction Acute inflammation of gallbladder	Constant, severe RUQ pain Elevated temperature Murphy sign Rebound tenderness Leukocytosis Mild hyperbilirubinemia Ultrasound: cholelithiasis, with or without other signs of gallbladder inflammation HIDA scan: nonvisualization of gallbladder
Choledocholithiasis	Stone in the CBD	History of abdominal pain, jaundice, light stool, dark urine Laboratory findings: obstructive jaundice picture Ultrasound: cholelithiasis with dilated ducts CT, MRC, PTC, ERCP—ductal stones
Acute cholangitis	Infected bile; septicemia	History same as choledocholithiasis but acutely ill patient with abdominal pain, jaundice, fever, chills; may also have hypotension and change in mentation (in acute suppurative cholangitis) Stone impacted in the CBD Stricture of the CBD (previous biliary surgery) Tumor obstructing the CBD (especially after an invasive diagnostic procedure that might have seeded the bile with bacteria) Laboratory findings: same as choledocholithiasis, plus elevated white blood cell count Ultrasound: same as choledocholithiasis, but gallbladder may have been removed previously if the etiology is a stricture
Biliary pancreatitis	Acute pancreatitis	Acutely ill, severe constant epigastric pain, with or without radiation through to the back Passage of small stones or sludge through the sphincter of Oddi Tenderness, guarding in upper abdomen markedly elevated serum amylase/lipase Ultrasound, CT scan, MRC cholelithiasis, with or without inflammatory mass in pancreas
Gallstone ileus	Cholecystenteric fistula Very large gallstone(s) Stone obstructing intestine (usually distal ileum)	Elderly debilitated patient Incomplete bowel obstruction Radiograph shows bowel obstruction (usually distal small bowel) May show air in biliary tree and may see large stone obstructing Ultrasound: ±stone in gallbladder and air in biliary tree CT: all of the above

CBD, common bile duct; CT, computed tomography; ERCP, endoscopic retrograde cholangiopancreatography; HIDA, hepatobiliary iminodiacetic acid, a radionuclide biliary scan; MRC, magnetic resonance cholangiography; PTC, percutaneous transhepatic cholangiogram; RUQ, right upper quadrant.

GALLBLADDER CANCER

Gallbladder cancer is the most common cancer of the biliary tract and the sixth most common cancer of the GI tract. The incidence peaks at the seventh decade of life, with a 3:1 female-to-male ratio. There are a number of risk factors for gallbladder cancer. Gallstones are the most common risk factor. Up to 75% of patients with this gallbladder cancer are noted to have cholelithiasis. Patients with gallbladder polyps 1.5 cm

or greater in diameter have a 46% to 70% prevalence of cancer. An anomalous junction of the pancreaticobiliary duct has been noted in approximately 10% of patients with gallbladder cancer. Another risk factor for gallbladder cancer is a porcelain gallbladder, which is characterized by calcification of the gallbladder wall. Carcinoma associated with porcelain gallbladder has been estimated at approximately 20%. Prophylactic cholecystectomy is generally recommended for any finding of gallbladder wall calcification on imaging studies. Other risk factors include primary sclerosing cholangitis, gallbladder infection with *E. coli* and/or *Salmonella* species, and exposure to certain industrial solvents and toxins.

Thirty percent of these tumors are diagnosed incidentally during cholecystectomy, and cancer is found in 0.3% to 1% of all cholecystectomy specimens. Symptoms of early-stage disease are often directly caused by gallstones rather than the cancer. The most common presenting symptom is RUQ pain similar to previous episodes of biliary colic but more persistent. Patients with more advanced cancer have vague RUQ pain, weight loss, and malaise. Jaundice is present in approximately 50% of such patients because these cancers tend to spread early through direct extension into the liver and adjacent structures in the porta hepatis causing biliary obstruction, and by metastasizing to the regional lymph nodes.

Physical examination may show a mass in the RUQ of the abdomen, which may not be recognized as a neoplasm if the patient has acute cholecystitis.

Suggestive ultrasound findings include thickening or irregularity of the gallbladder, a polypoid mass, or diffuse wall calcification indicative of porcelain gallbladder. CT scan and MRCP accurately identify the extent of disease and are important imaging modalities to evaluate for metastatic disease. The correct diagnosis is made preoperatively in only 10% of cases.

Early and mucosal adenocarcinoma confined to the gallbladder wall is often identified after routine laparoscopic cholecystectomy. Because the overall 5-year survival rate is as high as 80%, cholecystectomy alone with negative resection margins (including the cystic duct margin) is adequate therapy. Patients with a preoperative suspicion of gallbladder cancer should undergo open cholecystectomy. Larger tumors abutting or growing into the liver parenchyma are treated with a liver wedge resection of the gallbladder fossa and a regional lymphadenectomy. Advanced tumors may require a formal liver resection. Porta hepatis lymphadenectomy lacks the standardization associated with other abdominal lymphadenectomies because of the proximity of vital structures and the organ's lack of a mobile mesentery. Moreover, despite radical approaches, the 5-year survival rate remains poor (<5% at 5 years) unless the cancer is detected incidentally as a small focus within a gallbladder removed for symptomatic stone disease.

BILE DUCT MALIGNANCIES

Cancer of the bile ducts, called cholangiocarcinoma, accounts for approximately 3% of all GI malignancies. Anatomically, cholangiocarcinomas are classified as intrahepatic (arising proximal to the bifurcation of the left and right hepatic ducts) and extrahepatic. Extrahepatic cholangiocarcinoma is further divided into perihilar (including the confluence of the left and right hepatic ducts to the insertion of the cystic duct into the CBD) and distal segments (from the insertion of the cystic duct into the common duct to the ampulla of Vater). Extrahepatic cholangiocarcinoma is by far the most common, with 50% of cases having perihilar disease and 40% of cases having distal segment disease. Intrahepatic cholangiocarcinoma represents only about 10% of all

bile duct malignancies.

Bile duct cancer occurs with equal frequency in both sexes, usually affecting individuals between 50 and 70 years of age. As with gallbladder cancer, chronic inflammatory processes often precede the development of overt malignancy. The risk of bile duct malignancy is significantly higher in patients with PSC (which is strongly associated with ulcerative colitis). Other risk factors include choledochal cysts, infection with the parasitic liver flukes *Opisthorchis viverrini* or *Clonorchis sinensis*, toxic exposures, chronic liver disease, obesity, and genetic disorders (specifically, Lynch syndrome and biliary papillomatosis). Approximately one-third of patients with bile duct carcinoma have associated gallstones. Many cholangiocarcinoma patients do not have a specific risk factor.

Histologically, the lesions are usually mucin-producing adenocarcinomas. In general, bile duct cancers are slow-growing, locally advanced tumors that rarely metastasize to distant sites. However, because of the anatomic relationships of the extrahepatic ducts to the liver, portal vein, and hepatic artery, curative resection of these lesions is the exception rather than the rule.

Common symptoms relate to local growth resulting in biliary obstruction. This leads to jaundice, pruritus, dark urine, and clay-colored stools. Other common presenting symptoms include weight loss, abdominal pain, and fever; cholangitis is rare. In contrast to the fluctuating jaundice that is often seen in patients with common duct calculi, the jaundice associated with bile duct cancers is progressive. On physical examination, hepatomegaly may be found. A palpable, nontender gallbladder in a jaundiced patient (Courvoisier sign) indicates that the site of the obstructing tumor is distal to the junction of the cystic duct with the common duct, although this finding is not specific to bile duct malignancy. Distal cholangiocarcinomas presenting in this manner thus mimic the symptoms of pancreatic tumors.

Laboratory studies show a typical picture of cholestasis and biliary obstruction. Initial studies should include measurement of fractionated bilirubin, ALP, and serum aminotransferases. Abdominal ultrasound is typically the most helpful initial radiographic study. Although the cancer itself may not be visualized, ductal dilatation in the absence of stones suggests the diagnosis. Follow-up with CT or MRI is helpful in determining the extrahepatic extent of the tumors and providing information about the resectability and invasion of adjacent structures. PTC and ERCP are very helpful in demonstrating lesions, assessing intraductal tumor extent, and obtaining cytologic specimens. PTC is particularly useful for evaluation of the proximal lesions and establishing antegrade access for stenting these lesions.

Prognosis for cholangiocarcinoma is poor, with a 5-year survival of only 5% to 10%. Surgery provides the only possibility for cure, but achieving tumor-free margins can be challenging, and local recurrence is common. The surgical approach depends on the location of the lesion. Intrahepatic cholangiocarcinomas are typically treated with liver resections, but negative margins are achieved in <30% of patients. If resection is not possible, the tumor may be traversed with a guide wire and a stent passed through it to relieve the biliary obstruction. Perihilar tumors, also called Klatskin tumors, are best treated by resection and Roux-en-Y hepaticojejunostomy, often with the addition of a hepatic resection. The 5-year survival rate after resection of middle-third lesions is approximately 10%. If resection is not possible, the bile duct may be stented with an endoscopic or transhepatic approach. The operation of choice for distal CBD tumors is the Whipple procedure, which involves resecting the distal CBD, including the tumor, the pancreatic head, and the duodenum. Three anastomoses, connecting the pancreatic remnant, the hepatic duct, and the proximal GI

tract in sequence to a mobilized length of jejunum, must be performed after the resection. The 5-year survival rate after a Whipple procedure for a lesion of the distal third of the CBD is approximately 12% to 25%. If distal lesions are unresectable, palliation can be achieved through a surgical bypass or biliary stent.

CONGENITAL CHOLEDOCHAL CYSTS

Very uncommonly, cystic enlargements of the bile ducts occur that are thought to be congenital. These are more frequent in females (4:1 female-to-male ratio) and among the Asian population. Patients may present as asymptomatic after an imaging study performed for other reasons, or in the late teens or early 20s with pain and jaundice and rarely an upper abdominal mass. Choledochal cysts are best evaluated by CT scan initially and the specific anatomy further delineated by MRC or ERCP. Generally, it is recommended that these cysts be resected to address symptoms and the associated risk of bile duct cancer (20- to 30-fold increase risk over the general population). Following resection, a Roux-en-Y hepaticojejunostomy is performed to reestablish bile flow. Continued follow-up of these patients is important because anastomotic structures can occur, and patients should be surveyed for malignancy.

BILE DUCT INJURY AND STRICTURE

The majority of bile duct strictures result from iatrogenic injury during an operative procedure. The bile duct is especially susceptible to this because of a limited blood supply and no redundancy. Approximately 75% of injuries occur during simple cholecystectomy and involve division of the bile duct and its vasculature close to the liver. This underscores the importance of recognizing the anatomic variations of the biliary tree correctly and proceeding in a cautious, systematic fashion, even during routine cholecystectomy. Injuries can involve the common duct, the hepatic duct, or the left and right hepatic ducts. Although low, the incidence of bile duct injuries associated with laparoscopic cholecystectomy (0.4% to 0.6%) is about four times higher than that associated with open cholecystectomy. This incidence decreases with individual surgeon experience and is higher in operations performed for acute cholecystitis rather than those performed for biliary colic electively. Unfortunately, many iatrogenic injuries go unrecognized intraoperatively and declare themselves later as a subhepatic collection, iatrogenic occlusion, or delayed stricture formation.

When bile duct injury or anomaly is suspected intraoperatively, cholangiography should be performed to delineate the anatomy and suspected injury. Injuries to accessory ducts smaller than 3 mm that drain a small amount of liver parenchyma may be ligated. Otherwise the operation should be converted to an open procedure and an operative repair should be performed. If the injury involves <50% of the circumference of the duct, and the duct has not sustained significant devascularization, primary repair may be performed. A T-tube stent is placed and brought out through another location in the common duct to decompress the duct and stent the repair open. In more significant injuries involving >50% of the circumference or with obvious devascularization, a Roux-en-Y hepaticojejunostomy or choledochojejunostomy should be performed in order to avoid stricturing of a primary repair.

In the early postoperative period, previously unrecognized bile duct injuries may cause severe abdominal pain, jaundice, drainage of bile from an operatively placed drain or through the wound, signs of acute abdomen, or sepsis. Ultrasonography or CT scan may be obtained to detect or exclude an intra-abdominal bile

collection, which is called a *biloma*. Definition of the exact location of the ductal injury requires either ERCP or MRCP. A minor leak from an accessory hepatic duct is likely to heal spontaneously and merely requires the placement of a percutaneous drainage catheter in the subhepatic space under CT or ultrasound guidance. Leakage from a cystic duct is typically treated with ERCP placement of a stent. If major ductal injury is detected postoperatively, surgical reconstruction will need to be performed but should be delayed while the anatomy is defined, any sepsis resolves, and the local inflammation induced from the bile leak improves.

Late development of stricture leads to obstructive jaundice and recurrent cholangitis. Long-standing strictures may result in biliary cirrhosis and portal hypertension. Diagnosis of strictures is confirmed by MRC, ERCP, or PTC. Cholangitis should be managed with antibiotics and the stricture treated by bypassing the dilated proximal bile duct to a Roux-en-Y loop of jejunum. In the hands of experienced surgeons, excellent outcome of the operative repair is achieved in 70% to 90% of patients. For high-risk surgical candidates, stenting is an option.

BRIEF DESCRIPTION OF SELECTED PROCEDURES

Laparoscopic Cholecystectomy

Laparoscopic cholecystectomy has replaced open cholecystectomy as the preferred approach to the management of gallstone disease in most elective and many emergent situations. When performed electively in an otherwise healthy patient, most procedures can be done as day surgery. Even if the patient has serious comorbidities or if the surgery is done for acute cholecystitis, postoperative hospital stay is usually only 24 to 48 hours. The main reason patients can undergo this surgery with such a short hospital stay is the greatly reduced postoperative incisional pain when compared with that of open cholecystectomy. In addition to decreased postoperative pain and shorter length of stay, the advantages of the laparoscopic approach are reduced wound and pulmonary complications, and rapid recovery from the procedure with early return to normal activity.

The main risks associated with the laparoscopic approach are related to injury to the bile ducts, intestine, and major vessels, usually resulting from blind trocar insertion or the injudicious use of electrocautery. With greater experience of the operating surgeon, the risk of complications diminishes significantly. If anatomy is obscured because of the pathologic process or technical difficulties encountered with the laparoscopic approach, the laparoscopic procedure must be converted to an open approach. There is some controversy as to whether cholangiography should be performed routinely or selectively at the time of laparoscopic cholecystectomy. Most surgeons utilize a selective approach. If stones are found in the CBD on intraoperative cholangiography, they may be removed laparoscopically through the cystic duct or an incision in the CBD during the same operation depending on surgeon experience. Alternatively, ERCP with stone extraction and sphincterotomy may be performed postoperatively. Only if these options were not available would the laparoscopic procedure be converted to an open CBD exploration to extract the stones.

Open Cholecystectomy and CBD Exploration

Open cholecystectomy is generally performed through a right subcostal incision. After the abdomen is opened, the gallbladder is exposed and the gallbladder is dissected out of the gallbladder fossa. An IOC may

be performed through the cystic duct at any time to define the anatomy and confirm or exclude suspected choledocholithiasis. Both the cystic duct and artery are individually identified and ligated.

A common duct exploration is sometimes performed during a cholecystectomy. Absolute indications for this include a palpable common duct stone and common duct stones visualized on preoperative or IOCs. Relative indications include jaundice, acute biliary pancreatitis, ductal dilation, and small gallbladder stones. Operative cholangiogram is performed to confirm or exclude stones in the bile duct when only relative indications for bile duct exploration are present.

The procedure for open CBD exploration involves mobilizing the duodenum with a Kocher maneuver, identifying the duct and making a small longitudinal incision in the CBD. Then the lumen is irrigated with saline using flexible catheters to help flush out stones and debris from the duct. Inflatable balloon catheters are passed both proximally and distally in an attempt to extract stones. A small endoscope (choledochoscope) may be advanced through the opening and the duct thus carefully visualized both proximally and distally to determine whether residual stones are present. A variety of instruments, including stone forceps and collapsible wire baskets are available to remove stones that remain impacted and resist removal by the previous maneuvers. All stones, mucus, and debris are removed from the bile duct, and the duct is irrigated with saline. A T tube is then placed in the lumen of the duct, and the opening in the duct is closed around the T tube. A completion cholangiogram is obtained to ensure that no stones remain in the duct and that contrast flows freely in the duodenum. A closed drainage catheter is often left in the subhepatic space. When there are multiple stones, or the physician believes that there are stones left in the bile duct, it is prudent to perform an anastomosis between the bile duct and the GI tract (choledochoduodenostomy or choledochojejunostomy), so that residual stones may pass easily from the duct into the intestine.

The peritoneal drainage catheter is removed within 24 to 48 hours after the T tube has been clamped. Drainage of significant amounts of blood or bile requires further investigation. The typical T tube is left in place for 3 weeks, after which an injection of contrast material in the radiology department is obtained. If the dye flows freely into the duodenum and demonstrates no filling defects, the T tube may be removed. T tubes are typically pulled after an established track is present (3 to 6 weeks). If there is any concern about interpretation of the cholangiogram, the T tube is left in place for a longer period of time and the x-ray study is repeated.

Occasionally, despite thorough common duct exploration, a filling defect is noticed in the postoperative T-tube cholangiogram, indicating a missed or retained stone. In approximately 20% of patients, these stones pass spontaneously, especially if they are small. Under such circumstances, the T tube is left in place for 4 to 6 weeks, and the cholangiogram is repeated. If stones remain, they may be extracted with the use of ERCP techniques. Alternatively, the T-tube tract can be used to advance a wire basket into the duct under fluoroscopy, so that the stones might be retrieved. In the rare circumstances where none of these methods is successful, operative reexploration of the duct is necessary.

Endoscopic Extraction of CBD Stones

Most CBD stones are removed by ERCP and sphincterotomy. Sphincterotomy of the sphincter of Oddi is performed by a special cautery wire passed through the duodenoscope into the sphincter. The common duct is then cleared of stones and debris using special balloon catheters or wire baskets also passed through the

duodenoscope. When performed electively, this is usually an outpatient procedure. Any coagulopathy should be corrected before the procedure. If a stone cannot be extracted, jaundice can be relieved by inserting a stent with one end above the stone and the other in the duodenum. This stent is left in place, providing biliary decompression until ERCP extraction can be attempted again or surgical stone removal can be arranged. Potential complications of ERCP with sphincterotomy and stone manipulation are postprocedure pancreatitis, GI bleeding (1% to 2%), and duodenal or common duct perforation (0.3%).

SUGGESTED READINGS

Ayub K, Imada R, Slavin J. Endoscopic retrograde cholangiopancreatography in gallstone-associated acute pancreatitis. *Cochrane Database Syst Rev*. 2004;18(4):CD003630.

da Costa DW, Boerma D, van Santvoort HC, et al. Staged multidisciplinary step-up management for necrotizing pancreatitis. *Br J Surg*. 2014;101(1):e65–e79.

European Association for the Study of the Liver. EASL Clinical Practice Guidelines on the prevention, diagnosis and treatment of gallstones. *J Hepatol*. 2016;65(1):146–181.

Luu MB, Deziel DJ. Unusual complications of gallstones. *Surg Clin North Am*. 2014;94(2):377–394.

Sample Questions

Questions

Choose the best answer for each question.

1. The blood supply to the gallbladder is a branch of the
 - A. gastroduodenal artery
 - B. proper hepatic artery
 - C. right hepatic artery
 - D. right gastric artery
 - E. superior mesenteric artery
2. Bile consists of
 - A. albumen, bile acids, triglycerides
 - B. bile acids, triglycerides, phospholipids
 - C. albumen, cholesterol, bile acids
 - D. bile acids, lecithin, cholesterol
 - E. lipopolysaccharide, bile acids, albumen
3. Which laboratory results would be most consistent with biliary obstruction from choledocholithiasis?
 - A. normal ALP and high total bilirubin
 - B. high AST and high total bilirubin
 - C. high AST and high ALT
 - D. normal ALP and normal ALT

E. high total bilirubin and high ALP

4. A 60-year-old male who is status post open repair of abdominal aortic aneurysm rupture has been in the intensive care unit for the past 2 weeks since on a ventilator with total parenteral nutrition. He is responsive and able to communicate. He complains of upper abdominal pain that he locates in the RUQ/epigastric area. White blood cell count is now 12,500 and the ALP, AST, and ALT are elevated. The total bilirubin is normal. The best test to use to diagnose this patient's condition is
- A. CT scan of abdomen
 - B. HIDA scan
 - C. ultrasound of the RUQ
 - D. MRCP
 - E. abdominal series
5. A 72-year-old man comes to the clinic because his wife noticed that his eyes are yellow. Recently, he has found that his urine is dark and his stool is light in color. He also has a diminished appetite but otherwise is feeling well without other complaints. His past medical history is unremarkable. He smoked cigarettes for 30 years but quit 15 years ago. On examination, he is afebrile and his vital signs are normal. He is deeply jaundiced and when examining the abdomen, a nontender smooth globular mass is found in the RUQ. The rest of his examination is normal. Which of the following is the most likely diagnosis in this patient?
- A. Bile duct cancer
 - B. Choledocholithiasis
 - C. Choledochal cyst
 - D. Biliary stricture
 - E. Gallstones

Answers and Explanations

1. Answer: C

The cystic artery is a branch of the right hepatic artery. The cystic artery branches into an anterior and posterior branch before joining the gallbladder. Both of these branches will require ligation when performing a cholecystectomy. For more information on this topic, please see the section on Anatomy.

2. Answer: D

The three components of bile (bile acids, lecithin, and cholesterol) are normally balanced, but when one component of bile is present in a higher concentration, the formation of gallstones (cholesterol, bile, mixed) can occur. For more information on this topic, please see the section on Pathogenesis of Gallstones (Cholelithiasis).

3. Answer: E

Patients with choledocholithiasis can present with biliary obstruction resulting in a high total bilirubin

and ALP. AST and ALT are more likely elevated in the case of liver inflammation like hepatitis. Patients with biliary obstruction can have an elevated AST and ALT alone, but the ALP and total bilirubin values are relatively more elevated. For more information on this topic, please see the section on Laboratory Tests.

4. Answer: C

The presentation is consistent with possible cholecystitis. This clinical presentation is typical for acalculous cholecystitis in a sick patient who has been NPO. A HIDA scan in this situation would have a high false-positive rate because the patient is NPO. A CT scan would not be as definitive as ultrasound but would be the test of choice if you were considering other possible etiologies. MRCP and an abdominal series would not be helpful. For more information on this topic, please see the section on Imaging Studies.

5. Answer: A

When a patient presents with jaundice and acholic stools, a bile duct obstruction is likely present. Gallstones alone do not cause a bile duct obstruction. The other diagnoses listed may be associated with obstructed jaundice. Given the patient's age and the presentation along with a distended gallbladder (Courvoisier sign), the most likely diagnosis is a pancreaticobiliary malignancy. For more information on this topic, please see the section on Bile Duct Malignancies.

Pancreas

Anthony G. Charles, Steven J. Eskind, and Christopher Steffes

The pancreas is responsible for a variety of endocrine and exocrine functions. Diseases affecting the pancreas are common and include congenital, inflammatory, infectious, traumatic, and neoplastic processes, which may affect both the endocrine and exocrine functions. It is not the intent of this chapter to reintroduce details of pancreatic embryology, anatomy, and physiology, yet an appreciation of these are paramount to an understanding of pancreatic disease and those operations that deal with pancreatic pathology. Important variations of pancreatic anatomy are discussed below. Otherwise, we recommend referral to your first-year medical school textbooks in order to review basic information regarding pancreatic anatomy and physiology.

ANATOMY

The pancreas is a retroperitoneal gland that is divided into four distinct parts: head, neck, body, and tail (Figure 17-1). The head of the pancreas is located within the “C-loop” of the duodenum. The superior mesenteric vein (SMV) defines the junction of the head and neck of the gland. The uncinate process makes up a portion of the posterior and inferior head. The neck of the gland is the portion directly overlying the SMV, and the body extends to the left of the SMV. The tail is the most distal portion of the gland and extends toward or abuts the splenic hilum. The anatomic dividing line between the body and the tail is ill-defined, with lesions of the body or tail usually being managed similarly.

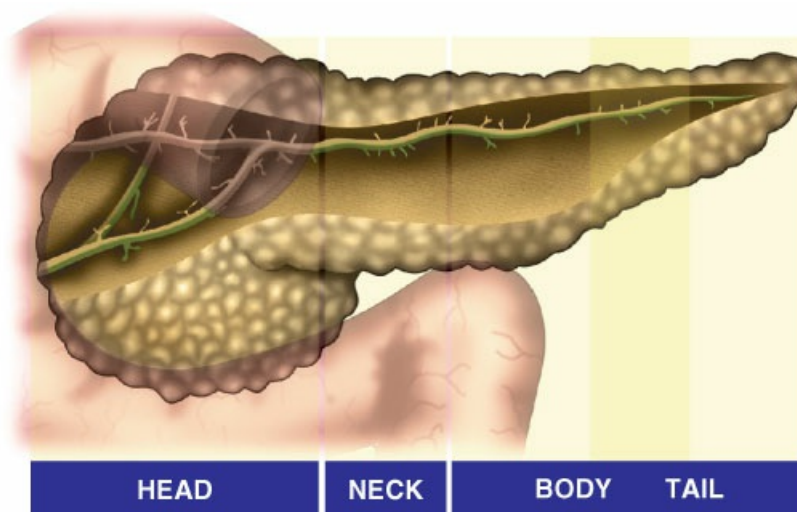

Figure 17-1 The pancreatic gland is divided into four distinct parts including the head, neck, body, and tail. The superior mesenteric vein runs under the neck of the gland. Diagram taken from the Internet Encyclopedia of Science. (Drawing by Matthew Campbell.)

Embryology and Ductal Anatomy

Understanding pancreatic embryology and development provides great insight into pancreatic ductal anatomy. At 30 days' gestation, the endoderm lining the duodenum forms the ventral and dorsal pancreatic buds. As the second portion of the duodenum forms its C-shape, the ventral pancreatic bud, which will become the uncinate process, rotates clockwise to lie inferior to the dorsal bud, which forms the head, body, and tail (Figure 17-2). By 6 weeks' gestation, the dorsal and ventral pancreatic buds are contiguous with each other, and during the 8th week, the parenchyma and ducts of the dorsal and ventral pancreatic buds fuse. Most commonly, the duct of Wirsung (main pancreatic duct) is formed by the fusion of the distal portion of the dorsal pancreatic and the ventral pancreatic ducts. The duct of Wirsung typically forms a common channel with the common bile duct and enters the duodenum at the ampulla of Vater and the sphincter of Oddi (the major papilla). The distal portion of the dorsal pancreatic duct may persist as the duct of Santorini (accessory pancreatic duct; Figure 17-3A) or be totally obliterated (Figure 17-3B).

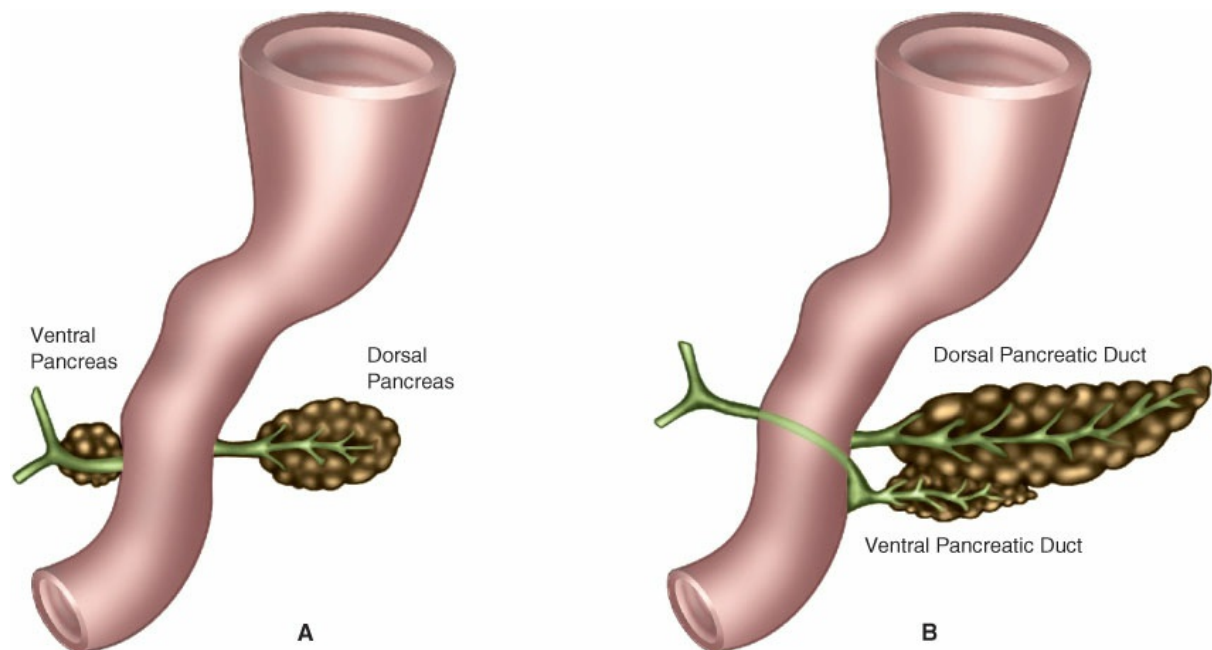

Figure 17-2 Dorsal and ventral pancreatic buds. A, Prior to migration. B, After migration. (Drawing by Matthew Campbell.)

There are a variety of variations in normal pancreatic ductal anatomy (Figure 17-3A, B). Approximately 10% of the population have ventral and dorsal pancreatic ducts that do not fuse completely (Figure 17-3C–E), which results in a persistent dominant dorsal duct. These variations, where the majority of the dorsal pancreas empties into the duodenum via the accessory duct of Santorini and a portion of the pancreatic head and uncinate process empties via the major papilla, are often grouped together and are called *pancreas divisum*. Ninety percent of patients with pancreas divisum are asymptomatic, yet certain other patients with this

embryologic anomaly can develop recurring attacks of acute pancreatitis. It is suspected that the minor duct orifice in patients with symptomatic pancreatic divisum is too small for the volume of pancreatic secretions coming from the body and tail of the pancreas. This relative obstruction at the minor papilla can lead to excessively high intrapancreatic dorsal ductal pressure during active secretion, which in turn can result in ductal distension, pain, and in some cases, pancreatitis. Figure 17-4 demonstrates an endoscopic retrograde cholangiopancreatography (ERCP) obtained via both major and minor pancreatic ducts.

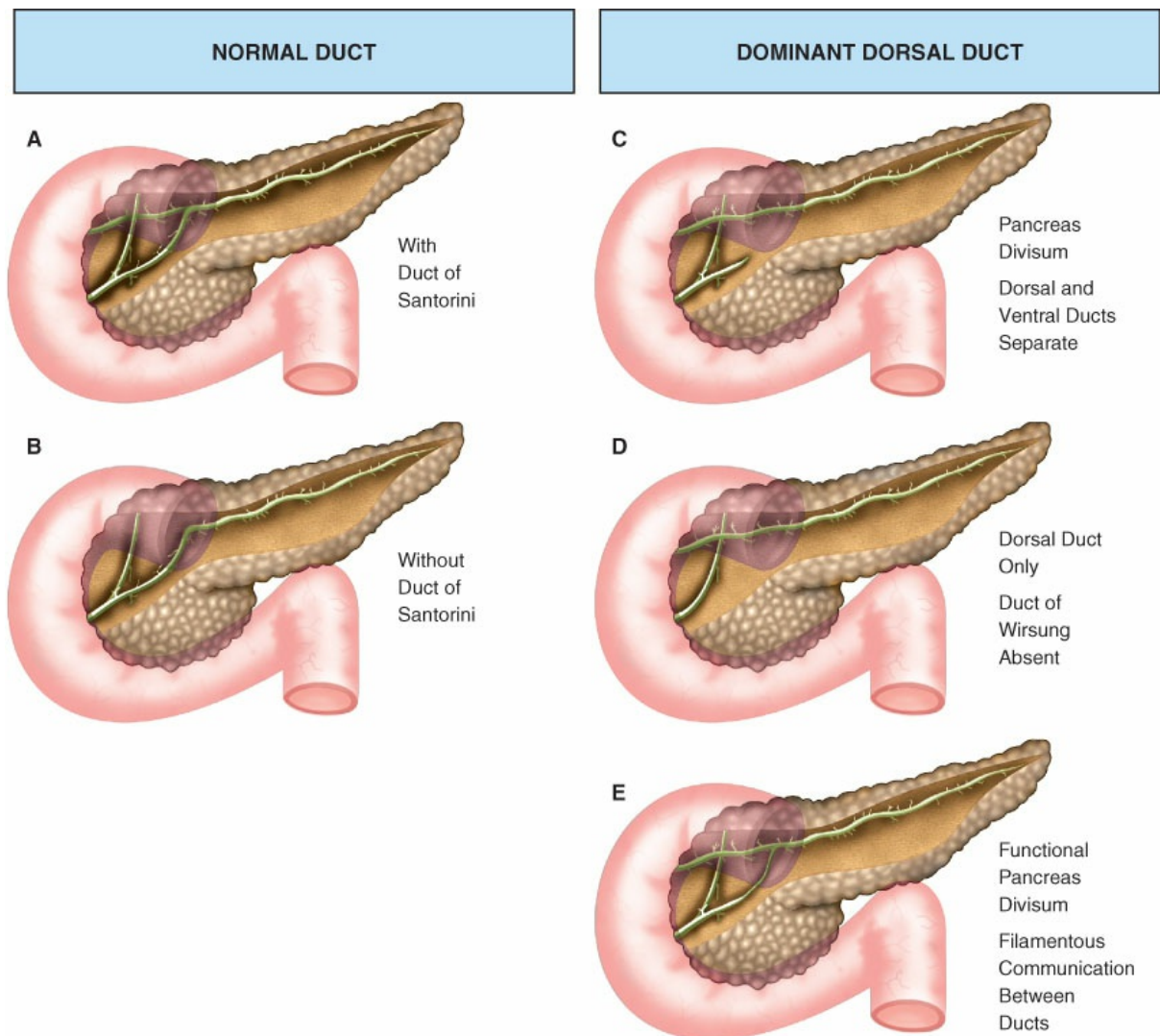

Figure 17-3 Common pancreatic ductal anatomic variations. (Drawing by Matthew Campbell.)

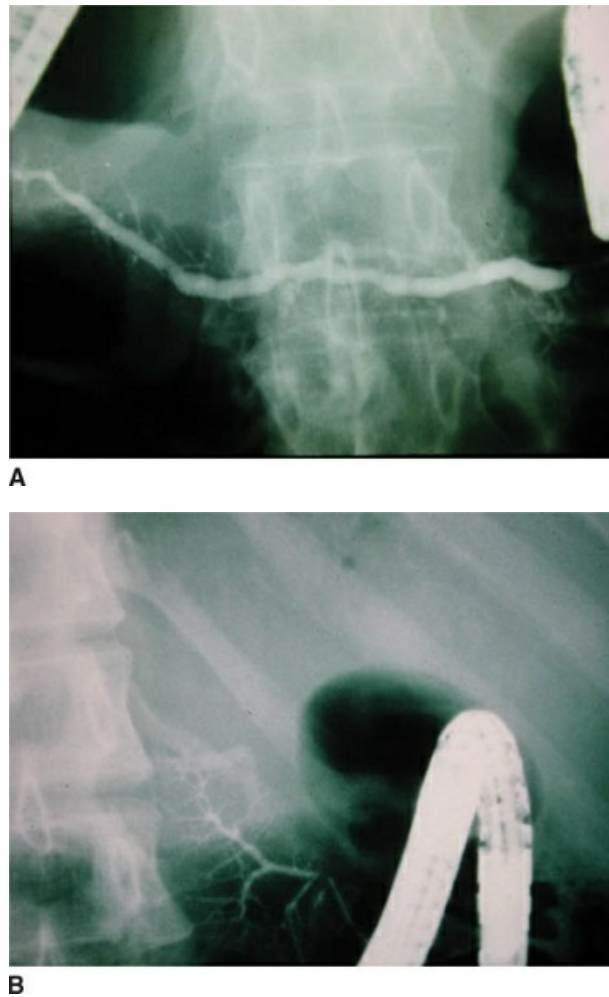

Figure 17-4 Endoscopic retrograde cholangiopancreatography study demonstrating pancreas divisum. Both the major and minor ducts have been imaged independently. **A**, Major pancreatic duct. **B**, Minor pancreatic duct. (Reprinted with permission from Gold SB, Carey LC. Pancreas divisum. In: Cameron JL, ed. *Current Surgical Therapy*. 8th ed. Philadelphia, PA: Elsevier Mosby; 2004:473.)

A second pancreatic developmental anomaly is called *annular pancreas*. Less common than pancreas divisum, annular pancreas results from the incomplete rotation of the ventral pancreatic bud, thereby encircling the second portion of the duodenum by a ring of pancreatic tissue. It is a rare cause of duodenal obstruction seen in infants and children. Treatment involves surgical bypass of the pancreatic tissue causing the obstruction (duodenojejunostomy) and specifically avoids division of the pancreatic parenchyma, which would result in a high rate of pancreatic fistula.

PANCREATIC VASCULAR ANATOMY AND INNERVATION

Arterial Blood Supply

Patient outcomes following any operation often rely upon the proper identification of normal and common vascular variations, and therefore, a thorough understanding of vascular anatomy is of paramount importance, especially in pancreatic operations. The practicing pancreatic surgeon must know the basic anatomy as well as

common variations.

Celiac Axis

The celiac artery supplies the embryological foregut and classically trifurcates into the left gastric, splenic, and common hepatic arteries. There are multiple common anatomic variations of this classic anatomy of the celiac artery (Figure 17-5). Figure 17-6 details the arterial and venous anatomy surrounding the pancreas. The celiac artery contribution to perfusion of the head of the pancreas and the duodenum is by means of the gastroduodenal artery (GDA) via its pancreaticoduodenal arcade; namely the superior anterior and posterior pancreaticoduodenal arteries. Perfusion to the body and tail of the pancreas originates from the pancreatic branches of the splenic artery and the dorsal pancreatic artery often coming from the GDA. A relatively common and critically important variation in hepatic artery anatomy is the fact that the right hepatic artery is missing or lacking in approximately 20% of individuals. In this case, the blood supply to the right lobe of the liver originates from the superior mesenteric artery (SMA) and is called a “replaced right hepatic artery.” If both a right hepatic artery and a second vessel from the SMA supplies the right liver, the latter vessel is termed a recurrent or accessory right hepatic artery. The replaced right or accessory vessels can easily be ligated or injured in the course of a pancreaticoduodenectomy if care is not taken to assess their presence on preoperative contrasted computed tomography (CT) scans or during the operations. A replaced left hepatic artery, seen in 20% of the population, originates from the left gastric artery.

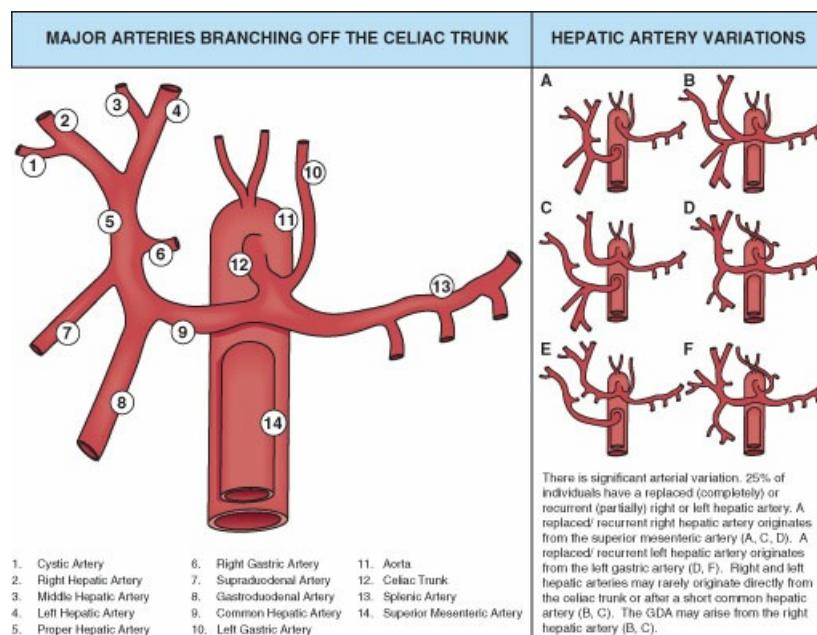

Figure 17-5 Celiac artery and its variations. GDA, gastroduodenal artery. (Drawing by Matthew Campbell.)

Superior Mesenteric Artery

The SMA supplies blood to the entire embryological midgut. It arises anteriorly from the aorta and is directly posterior to the pancreas. The artery passes inferiorly, just medial and anterior to the uncinate process, where it gives off its first branch, the inferior pancreaticoduodenal artery. This vessel splits into the anterior and posterior branches that anastomose with pancreaticoduodenal branches of the superior pancreaticoduodenal artery previously described. After passing the duodenum, the SMA enters the root of the mesentery, where it

supplies the entire small bowel and the right and transverse colon.

Celiac Axis—Superior Mesenteric Arterial Collaterals

A large number of people have a significant celiac artery stenosis, yet the vast majority of these individuals have no symptoms of chronic mesenteric ischemia because of the rich and extensive collateral vascular supply joining the celiac and SMA. The most common collateral pathways involving the celiac artery and SMA surrounding the duodenum and pancreas are shown in Figure 17-6 and involve the pancreaticoduodenal vessels. The dorsal pancreatic artery may arise from a variety of sites and serves to interconnect the celiac artery and SMA at multiple sites. Not only do the celiac and SMA communicate via collateral circulation, but the inferior mesenteric artery also communicates with the SMA via other collaterals.

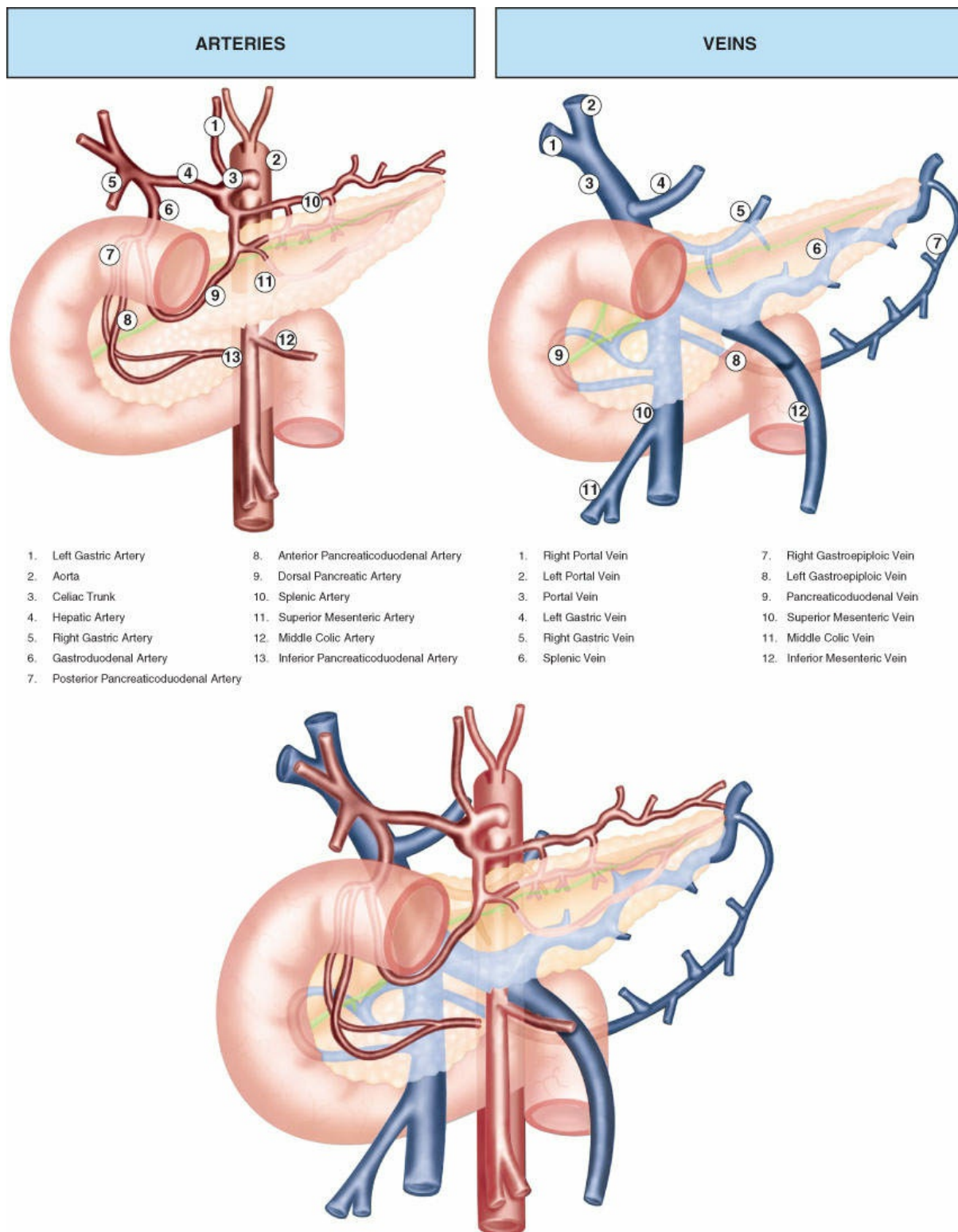

Figure 17-6 Arterial vascular arcades supplying the duodenum and pancreas. (Drawing by Matthew Campbell.)

Venous Drainage

The venous drainage of the pancreas, duodenum, and spleen corresponds to the arterial supply (see Figure 17-6). The venous drainage of the body and tail of the gland is through draining branches that enter the splenic and the inferior pancreatic veins. The inferior mesenteric vein may join the portal system anywhere along the

splenic vein including the splenic–SMV junction. What must be remembered is that all blood flow from the small and large bowel returns via the portal system, and injury to this venous structure may result in bowel infarction.

Innervation

The pancreas receives both sympathetic (greater splanchnic) and parasympathetic (vagus) innervation, which are important in the gland's endocrine functions. Sensory signals indicative of pancreatic pain travel by afferent autonomic sensory nerve fibers. Pancreatic pain may result from neoplastic infiltration, inflammatory processes, or ductal obstruction. Two major theories are thought to explain the pain experienced by patients with pancreatitis, including increased intraductal or intraparenchymal pressures, and a neurogenic theory where immunologically activated cells or noxious substances irritate exposed nerve cells resulting in excruciating pain. Treatment of severe pain in patients with chronic pancreatitis may involve blocking the afferent nerves by celiac plexus neurolysis, which may be done by alcohol or neurolytic injection. Neurolysis may be done percutaneously using CT, intraoperatively, or endoscopically using ultrasound.

PHYSIOLOGY

Exocrine

The pancreas plays a major role in digestion and secretes 500 to 800 mL/day of isotonic, alkaline fluid containing electrolytes and digestive enzymes. The sodium and potassium concentrations equal those in plasma. Chloride concentrations vary inversely with bicarbonate secretion, which is very important in digestion. When acidic gastric contents ($\text{pH} < 3$) enters the duodenum, there is a release of secretin from the mucosa of the duodenum that stimulates the pancreas to secrete large volumes of bicarbonate-rich fluid ($\text{pH} > 8$).

Cholecystokinin (CCK) also weakly stimulates bicarbonate production. Intraluminal peptides, amino acids, and free fatty acids stimulate the release of duodenal CCK, which causes contraction of the gallbladder so that bile enters the duodenum to mix with pancreatic secretions and chyme to facilitate digestion and absorption.

The pancreas also secretes three types of digestive enzymes, including amylases, lipases, and proteases. Secretion of these is stimulated via neural and hormonal factors such as CCK, acetylcholine, vasoactive intestinal polypeptide (VIP), and secretin. Approximately 20 different digestive enzymes are secreted as inactive precursors (e.g., trypsin and chymotrypsin are secreted as trypsinogen and chymotrypsinogen) that are activated upon contact with the duodenal contents. Amylase is the *only* enzyme secreted in its active form, but it functions best at a pH of 7.0. There are numerous tests to assess the exocrine function of the pancreas.

Endocrine

The islets of Langerhans are populated with many different cell lines that produce a variety of peptide hormones, including insulin, glucagon, somatostatin, pancreatic polypeptide (PP), VIP, galanin, serotonin, amylin, pancreastatin, and chromogranin A (CgA). Islets are more abundant in the tail of the pancreas. The main endocrine role of islet cells is to control glucose homeostasis with a feedback mechanism that is based

upon glucose levels. α Cells secrete glucagon in response to low glucose levels, which results in glycogenolysis and rising blood glucose levels.

PATHOPHYSIOLOGY

Acute Pancreatitis

Acute pancreatitis is due to acinar cell injury, which allows activation of pancreatic enzymes outside of the pancreatic ducts and digestive tract. This results in the destruction of pancreatic and peripancreatic tissue. Grossly, the gland may be swollen, edematous, hemorrhagic, or even necrotic. Histologic changes range from interstitial edema and inflammation to hemorrhage and necrosis. Even when imaging fails to demonstrate necrosis, glandular destruction does occur on a microscopic level. The disease ranges in severity from mild and self-limited to severe and life threatening. The Atlanta Classification defines acute pancreatitis as an acute inflammatory process of the pancreas with variable involvement of other regional tissues or remote organ systems. The diagnosis of acute pancreatitis is secured when at least two of these three criteria are met: the patients presenting signs and symptoms are consistent with the diagnosis (see below for signs and symptoms), the serum amylase or lipase is elevated and CT scans demonstrate typical radiographic findings. The Atlanta Classification system introduces uniformity into the terminology and definition of various terms used to describe acute pancreatitis, as outlined in Table 17-1.

TABLE 17-1 Definition of the Grades of Severity of Acute Pancreatitis

Term	Definition
Mild acute pancreatitis	No local complications No systemic complications
Moderately severe acute pancreatitis	Moderate local complications that resolve (acute fluid collections causing pain, fever, or an inability to eat) Transient organ failure of less than 48 hr
Severe acute pancreatitis	Intense local complications (necrosis, infected necrosis, pseudocysts) Persistent MSOF
Local Peripancreatic Complications of Acute Pancreatitis	
Acute fluid collections	Ill-defined collection of sterile fluid located in or about the pancreas, appearing early in the course of acute pancreatitis; lack of a wall of granulation of fibrous tissue; spontaneous regression usually occurs; if it persists, it develops into a pancreatic abscess or pseudocyst
Pancreatic necrosis	Diffuse or focal area(s) of nonviable pancreatic parenchyma typically associated with peripancreatic fat necrosis; nonenhanced pancreatic parenchyma
Acute pseudocyst	Collection of pancreatic juice enclosed by a wall of fibrous granulation tissue, which arises as a result of acute pancreatitis, pancreatic trauma, or chronic pancreatitis, occurring at least 4 wk after the onset of symptoms, is round or ovoid and most often sterile; when pus is present, the lesion is termed a <i>pancreatic abscess</i> .
Pancreatic abscess	Circumscribed, intra-abdominal collection of pus, usually in proximity to the pancreas, containing little or no pancreatic necrosis, which arises as a consequence of acute pancreatitis or pancreatic trauma; often 4 wk or more after onset; pancreatic abscess and infected pancreatic necrosis differ in clinical expression and in the extent of associated necrosis.

MSOF, multisystem organ failure.

Adapted from the 2012 revision of the Atlanta Classification consensus.

Etiology

Alcohol ingestion and biliary calculi account for 85% of cases of acute pancreatitis. Other etiologies of pancreatitis include metabolic, mechanical, postoperative, traumatic, vascular, infectious, genetic, and autoimmune (Table 17-2). In patients with pancreatitis related to alcohol consumption, the first episode of pancreatitis is usually preceded by 6 to 8 years of heavy alcohol ingestion. These patients often experience recurring acute attacks, which are frequently related to continued alcohol consumption. After multiple attacks of acute pancreatitis, the pancreatic ductal system becomes permanently damaged and leads to the development of chronic pancreatitis. Alcohol may contribute by causing secretions with a high protein content that precipitate and block small pancreatic ductules. The mechanism by which hyperlipidemia, hypercalcemia, and medications such as corticosteroids, thiazide diuretics, furosemide, estrogens, and azathioprine promote the disease is unknown.

TABLE 17-2 Etiologic Factors of Acute Pancreatitis

Metabolic	Alcohol, hyperlipidemia, hypertriglyceridemia, hypercalcemia (hyperparathyroidism), uremia, pregnancy, scorpion venom
Mechanical	Cholelithiasis, pancreas divisum, duct obstruction (ascaris, tumor, etc.), ERCP, ductal bleeding, duodenal obstruction, duct obstruction from scar secondary to prior episodes of pancreatitis, sphincter of Oddi dysfunction
Postoperative and traumatic	0.8%–17% gastric procedures, 0.7%–9.3% biliary procedures, direct pancreatic injury or trauma, injury to pancreatic blood supply, obstruction of the pancreatic duct at the duodenum, cardiopulmonary bypass (ischemia)
Vascular	Periarteritis nodosa, lupus erythematosus, atheroembolism
Infectious	Mumps; coxsackie B virus; cytomegalovirus; <i>Cryptococcus</i> ; <i>Enterovirus</i> ; hepatitis A, B, or C; Epstein-Barr virus; herpes simplex virus; echovirus; <i>Ascaris</i> infestation
Hereditary, genetic	Hereditary form of autosomal dominant, cystic fibrosis, pancreas divisum, familial pancreatitis, tropical pancreatitis
Autoimmune	Autoimmune pancreatitis
Medications	Many medications may cause pancreatitis
Idiopathic	Unknown

ERCP, endoscopic retrograde cholangiopancreatography.

Mechanical causes of pancreatitis include anything that may obstruct the pancreatic duct. This includes gallstones, tumors, trauma, and parasitic diseases among others. Gallstones are the most common mechanical cause of pancreatitis, and it is estimated that 60% of nonalcoholic patients with pancreatitis have gallstones. How choledocholithiasis can cause pancreatitis is not fully understood and may be due to reflux of bile into the pancreatic duct or markedly increased pancreatic ductal pressures. Experimentally, at physiologic pressures, bile does not cause pancreatitis when introduced into the pancreatic duct. It may be that the mixing of bile and pancreatic juice leads to the formation of a highly toxic substance to the pancreas. Post-ERCP pancreatitis can develop in as many as 1% to 5% of patients, and it may be caused by an acute increase in intraductal pressure during injection of contrast.

Approximately 8% to 10% of cases of pancreatitis have no recognizable etiology (idiopathic pancreatitis), but the majority of these cases may be related to biliary tract sludge (microlithiasis), congenital causes (pancreatic divisum), or autoimmune IgG4 pancreatitis.

Clinical Presentation and Evaluation

Patients with acute pancreatitis have noncrampy, constant, severe epigastric abdominal pain that typically radiates to the back. The pain may be alleviated by sitting or standing. It is associated with nausea and vomiting. Physical examination is characterized by fever, tachycardia, and upper abdominal tenderness with guarding. Patients may develop an adynamic ileus with abdominal distention. Generalized abdominal and rebound tenderness suggestive of an acute abdomen may also occur in severe pancreatitis. If there is retroperitoneal bleeding from severe acute pancreatitis, blood may dissect into the posterior retroperitoneal soft tissue causing a flank hematoma known as Grey Turner's sign or up the falciform ligament resulting in a periumbilical ecchymosis called Cullen's sign.

Laboratory evaluation usually demonstrates a leukocytosis with an elevated serum amylase and lipase. An elevation of the serum amylase level 1.5 times the normal limit with a lipase value of 5 times the normal limit have a 95% sensitivity in confirming this diagnosis. Used individually, a serum amylase level three times normal has a 95% specificity, but a lowered sensitivity of 61%. The serum amylase rises quickly within the first 12 hours after admission and usually returns to normal after 3 to 5 days. Severe cases of pancreatitis can initiate a systemic inflammatory response syndrome (SIRS) with the activation of inflammatory mediators (cytokines, lymphocytes, the complement cascade). This SIRS response may look like severe sepsis and cause injury to other organs distinct from the pancreas, such as acute kidney injury, acute respiratory distress syndrome (ARDS), and cardiovascular instability, in addition to hyperglycemia and hypocalcemia, elevated blood urea nitrogen (BUN) and creatinine levels, and hypoxemia as a result of injury to the liver, lungs, and kidneys.

The differential diagnosis of acute pancreatitis includes acute cholecystitis, perforated peptic ulcer, acute mesenteric ischemia, esophageal perforation, and myocardial infarction. It is important to note that not all patients with an acute abdomen and elevated amylase have pancreatitis, as outlined in Table 17-3.

TABLE 17-3 List of Disease Processes That May Result in Hyperamylasemia

Perforated Ulcer	Ovarian Tumor or Cyst
Ischemic bowel	Lung cancer
Small bowel obstruction	Prostate cancer
Renal failure	Diabetic ketoacidosis
Salivary gland infection	Macroamylasemia
Ectopic pregnancy	

Patients with suspected acute pancreatitis should be evaluated radiographically with (1) a chest x-ray to look for intrathoracic complications and to exclude free air (pneumoperitoneum); (2) plain and upright abdominal x-rays to look for possible calcifications (indicating chronic pancreatitis) or bowel obstruction; and

(3) ultrasonography to look for gallstones, common duct dilatation, pancreatic enlargement, and peripancreatic fluid collections. Ultrasonography may be of limited value in obese patients or in patients with significant amounts of bowel gas overlying the pancreas.

In most cases, a CT scan is not required in order to arrive at a diagnosis of acute pancreatitis (see Atlanta definition). When the diagnosis remains unclear, the CT scan can resolve uncertainty and prove diagnosis. Typical radiographic findings on CT scans range from peripancreatic fluid and pancreatic edema in nearly all patients at the time of presentation to pancreatic necrosis, which most commonly is seen days to weeks after their initial presentation in the setting of severe acute pancreatitis.

Pancreatic tissue that does not enhance with intravenous (IV) contrast is diagnostic of pancreatic necrosis. The radiographic diagnosis of pancreatic necrosis, however, is not an indication for surgical intervention, and most patients with necrosis without infection recover without surgery. Other imaging modalities including magnetic resonance cholangiopancreatography (MRCP) may benefit selected cases by noninvasively visualizing the bile duct and pancreas.

Prognosis

A patient's outcome following an episode of acute pancreatitis is directly related to the severity of the pancreatitis and the SIRS reaction. The Atlanta Classification discussed previously provides definitions for the different levels of severity of acute pancreatitis as well as its complications (see Table 17-1). Grading systems for the severity of pancreatitis at the time of presentation are used to predict the risk for subsequent complications. Ranson developed one of the first clinical grading systems for pancreatitis, which relies upon readily measured laboratory and clinical variables (Ranson criteria) at the time of a patient's presentation to the hospital (Table 17-4). Five variables are measured on admission, and six additional variables are measured over the ensuing 48 hours. The presence of three or more criteria indicates severe pancreatitis and is associated with an increased incidence of local and systemic complications. Clinically, this is very useful, because it identifies those patients who are in need of more aggressive resuscitation, care, and monitoring at the time of admission to the hospital. It should be emphasized that neither the serum amylase nor lipase are included in Ranson criteria, and hence neither is reflective of the severity of the pancreatitis nor the likelihood of developing complications; they are only markers of acinar cell damage.

TABLE 17-4 Ranson's Criteria—Prognostic Factors for Major Complications or Death

	Nonbiliary	Biliary
On Admission		
Age	>55	>70
WBC count	>16	>18
Glucose	>200 mg/100 mL	>220 mg/100 mL
LDH	>350	>400
SGOT (AST)	>250	>250
During the Initial 48 hr		

Hematocrit decrease	>10%	>10%
BUN increase	>5 mg/dL	>2 mg/dL
Calcium	<8 mg/dL	<8 mg/dL
Arterial PO ₂	<60 mm Hg	—
Base deficit	>4 mEq/L	>5 mEq/L
Fluid sequestration	>6 L	>4 L

AST, aspartate aminotransferase; BUN, blood urea nitrogen; LDH, lactate dehydrogenase; SGOT, serum glutamic oxaloacetic transaminase; WBC, white blood cells.

Finally, CT scans also yield prognostic information. Balthazar et al. developed a grading system on the basis of CT findings seen in Table 17-5. The severity of the attack was directly related to the development of pancreatic fluid collections. It is important to understand that acute pancreatitis is not a static disease, so a single CT scan at any one point in time might not truly reflect the severity of the disease at another point in time. In other words, although the typical case proceeds with a rapid resolution of signs and symptoms and improvement in laboratory studies, there are certain patients whose pancreatitis will worsen over time because of an exaggerated SIRS response. These patients fail to improve, if not deteriorate further, and serial CT scans are necessary to monitor the patient for surgically correctable complications.

TABLE 17-5 CT Grading System for Acute Pancreatitis

Grade	CT Finding
A	Normal pancreas
B	Pancreatic enlargement
C	Pancreatic inflammation and/or peripancreatic fat
D	Single peripancreatic fluid collection
E	Two or more fluid collections and/or retroperitoneal air

CT, computed tomography.

Treatment

Medical

Medical therapy for acute pancreatitis can be divided into general supportive therapy and the specific treatment of pancreatic inflammation or its complications. Efforts to reduce pancreatic secretion are achieved by withholding food until pain and tenderness resolve and the serum amylase and white blood cell (WBC) count return to normal. A rising or persistently elevated amylase level indicates ongoing acinar injury due to continued leakage usually secondary to persistent ductal obstruction.

Following more severe episodes of pancreatitis (i.e., those with a Ranson score of >2), it is important to maintain adequate tissue perfusion by monitoring hemodynamic parameters and maintaining adequate intravascular volume. Massive fluid sequestrations can occur in the retroperitoneum because of the peripancreatic inflammatory process much like that which occurs with a third-degree burn. In severe cases,

resuscitation with several liters of isotonic solution may be required. Fluid management is aided by the use of a urinary catheter, central venous line, or cardiac echocardiogram to assess inferior vena cava diameter and atrial filling. Thus, electrolytes and blood glucose require close monitoring.

Respiratory function with pulse oximetry is monitored carefully, because sympathetic pleural effusions, atelectasis, ARDS due to SIRS, hemidiaphragm elevation, and fluid overload may impair oxygenation. Intubation and aggressive ventilatory support are sometimes required.

All pharmacologic attempts at reducing pancreatic secretion, including anticholinergics, somatostatin analogues, inhibitors of the inflammatory cascade, specific enzyme inhibitors (e.g., aprotinin—a proteolytic enzyme inhibitor), and antacids have not demonstrated any significant benefit. Nasogastric suction is only clinically indicated in patients with significant nausea, vomiting, or abdominal distention, where its use might reduce the risk of aspiration. Numerous studies have shown that prophylactic antibiotics are not indicated in mild or moderate pancreatitis. Prophylactic antibiotic use in severe disease (more than three of Ranson's criteria) does not alter mortality but does prolong the time from presentation to infection at the expense of altering resistance patterns of the infecting pathogens. Therefore, prophylactic antibiotics are not indicated even in those patients with sterile necrosis. Antibiotics are important once infection is identified.

Nutritional support must also be provided to malnourished patients and to patients with severe disease who may not eat for a prolonged period. Early enteral nutrition is preferred over parenteral nutrition, and there is no difference in outcomes between nasogastric and nasojejunal feeding. Total parenteral nutrition may be required in patients without a functional gastrointestinal tract.

Surgical

Surgical indications for acute pancreatitis involve those operations that serve to prevent further episodes of pancreatitis and those that are required in order to deal with local peripancreatic complications.

First, patients with mild or moderate pancreatitis caused by cholelithiasis should undergo cholecystectomy during the current admission after resolution of symptoms. Cholecystectomy for gallstone pancreatitis reduces the risk of developing another bout of pancreatitis from approximately 50% to around 5% but does not affect, alter, or augment the attack of pancreatitis itself. If imaging or laboratory values are suggestive of choledocholithiasis or if the patient develops acute ascending cholangitis, an ERCP with sphincterotomy and stone extraction should be done preoperatively to clear the common bile duct.

In patients with severe gallstone pancreatitis, early cholecystectomy should not be done because of the significant morbidity and mortality of this procedure in these critically ill patients and the fact that this operation will not alter the course of the pancreatitis itself. ERCP with sphincterotomy and stone extraction is advisable only in patients with severe pancreatitis and a suspected gallstone impacted at the ampulla of Vater, evident by cholangitis or a persistently rising amylase. These patients should then be allowed to recover prior to cholecystectomy following resolution of the pancreatitis.

Early operative intervention in patients with sterile pancreatic necrosis carries prohibitive risks, and therefore, every effort should be made not to operate on patients with sterile necrosis until at least 2 to 3 weeks after its appearance, at which time indications for pancreatic necrosectomy for uninfected disease include persistent pain, enteric or biliary obstruction, or ongoing signs of SIRS. Only when there is infected pancreatic necrosis or surgical complications in other organs (see below) should one proceed with surgical

intervention.

Complications

Complications of acute pancreatitis can be local (peripancreatic) and/or systemic (multisystem organ failure; Table 17-6) and are directly related to the intensity of each patient's SIRS response. Local peripancreatic complications should be suspected when there is persistent or worsening abdominal pain and subsequent increases in serum amylase indicative of ongoing acute inflammation. Other local complications include common bile duct obstruction or gastric outlet obstruction due to compression by a fluid collection or inflammation within the head of the pancreas due to the pancreatitis. Rarely is any sort of intervention (e.g., biliary stent) necessary, because this usually resolves with time. Gastric outlet obstruction is treated by nasogastric decompression, fluid and electrolyte repletion, and possible surgical intervention to drain a compressing fluid collection. Another common complication of severe pancreatitis is splenic and/or portal vein (PV) thrombosis due to inflammation and edema in the pancreatic head, body, or tail. This may result in sinistral portal hypertension (left-sided portal hypertension) with the formation of large gastric varices that may hemorrhage. Definitive treatment for bleeding gastric varices resulting from sinistral portal hypertension is splenectomy. Another consequence of PV occlusion is acute mesenteric ischemia. Long-term complications may also affect exocrine function and require pancreatic enzyme replacement.

TABLE 17-6 Systemic Complications Associated with Severe Pancreatitis

Shock	Systolic blood pressure < 90 mm Hg
Pulmonary insufficiency	PaO₂/FiO₂ < 300
Renal failure	Creatinine ≥177 μmol/L or >2 mg/dL after rehydration
Gastrointestinal bleeding	500 mL in 24 hr
Disseminated intravascular coagulation	Platelets ≤100,000/mm³, fibrinogen <1.0 g/L, and fibrin split products >80 μg/L
Severe metabolic disturbances	Calcium ≤ 1.87 mmol/L or ≤7.5 mg/dL

The systemic complications of acute pancreatitis are thought to be a function of the cytokine storm and the consequential SIRS response. Multiple organ systems can be adversely affected in this situation, the most common being pulmonary insufficiency (ARDS), acute kidney injury, and cardiovascular instability. Each of these organ-specific complications is potentially life threatening, and management requires meticulous attention to details and supportive care.

Infected Pancreatic Necrosis

Pancreatic necrosis develops only in about 20% of patients with acute pancreatitis, and only about 5% of these patients develop secondary infection. Infected pancreatic necrosis is the number one determinant of mortality, which may be over 40%. The risk of infection is directly related to the extent of necrosis and usually occurs 2 to 3 weeks after the onset of severe necrotizing pancreatitis. Infected pancreatic necrosis should be suspected in those febrile patients with worsening organ dysfunction and a rising leukocytosis. A CT scan demonstrating edema surrounding the pancreas and demonstrating retroperitoneal air or air within the lesser

sac, as seen in Figure 17-7, is diagnostic.

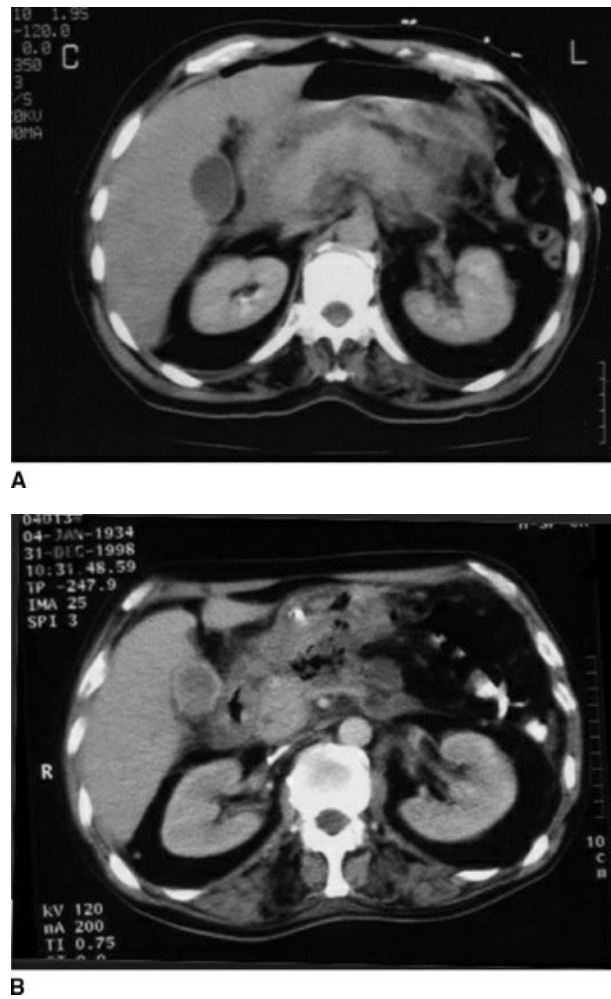

Figure 17-7 A, Computed tomography (CT) scan demonstrating edema and inflammation surrounding the majority of the pancreas. B, CT scan after 30 days in the same patient. Air is present within the lesser sac signifying infected pancreatic necrosis.

Infection by some organisms, however, does not produce air in the retroperitoneum. If the suspicion for infection is high, a CT-guided needle aspiration of the fluid collection may be appropriate. Fluid obtained should be sent for Gram stain and culture, including yeast. Prior prophylactic use of antibiotics, which is discouraged, may have substantially affected the organism resistance spectrum. If infection is identified, debridement, large-scale drainage, antibiotics, and supportive care are required. Although open necrosectomy was the only available treatment decades ago, minimally invasive and endoscopic procedures are now used to achieve source control in patients with infected pancreatic necrosis, resulting in significantly reduced morbidity and mortality rates. Open necrosectomy should be reserved for those critically ill patients who have failed more conservative and less invasive drainage procedures.

Peripancreatic Fluid Collections and Pseudocysts

The most common complication of pancreatitis is the development of an acute fluid collection in the peripancreatic area or, in more severe cases, at distant locations in the retroperitoneum. This complication is

caused by disruption of the pancreatic duct and the leakage of activated pancreatic enzymes into the mesentery and retroperitoneum causing edema formation. These persistent fluid collections around the pancreas are walled-off or contained by surrounding viscera and inflammatory tissue (collagen). Patients with peripancreatic fluid collections are at risk of developing complications specific to the collection location and therefore should be followed closely for symptoms of biliary obstruction or gastric outlet obstruction. Most acute fluid collections resolve spontaneously, but in those that persist, the collagen wall containing the fluid thickens or matures over time to form a well-defined pseudocyst, typically appearing some 3 to 4 weeks after onset of the acute pancreatitis. Defined as a collection of peripancreatic fluid contained in a cyst-like structure without an epithelial lining, pseudocysts may be communicating or noncommunicating, based upon whether the cyst is directly connected to the pancreatic duct. Pseudocysts may grow to a large size and can commonly cause symptoms related to the compression and obstruction of adjacent structures (mass effect), especially of the stomach, duodenum, or common bile duct. Internal or external drainage, depending on ductal anatomy evident on MRCP or ERCP, of these symptomatic pseudocysts is, therefore, recommended.

Asymptomatic small pseudocysts may be followed, but those that persist more than 1 year or are already >5 cm tend to enlarge and eventually cause obstructive symptoms, so pseudocyst drainage of these asymptomatic pseudocysts is indicated.

CT scans are the best imaging studies for pseudocyst evaluation (Figure 17-8). CT scans allow delineation of the cyst wall thickness and its relationship to the surrounding structures. This is critically important when planning surgery to address the pseudocyst. Mature pseudocysts, generally those more than 4 weeks "old," have thick walls suitable for suturing and may be treated in a variety of ways. External drainage of a communicating pseudocyst is contraindicated because doing so would only lead to a chronic pancreatic fistula or secondary infection. Communicating pseudocysts require internal drainage into the stomach, duodenum, or Roux limb because they communicate directly with the pancreatic duct. Internal drainage is accomplished by anastomosing the mature cyst wall directly to the stomach or other recipient drainage organ. During the procedure, a portion of cyst wall should be sent to pathology for frozen section evaluation to ensure that the cyst is not a neoplasm. Internal drainage is successful in over 90% of cases. Noncommunicating pseudocysts may be aspirated or drained percutaneously with little risk of reformation or fistula formation. In those centers with advanced endoscopic abilities, other forms of treatment are available, such as pancreatic stenting and transgastric decompression.

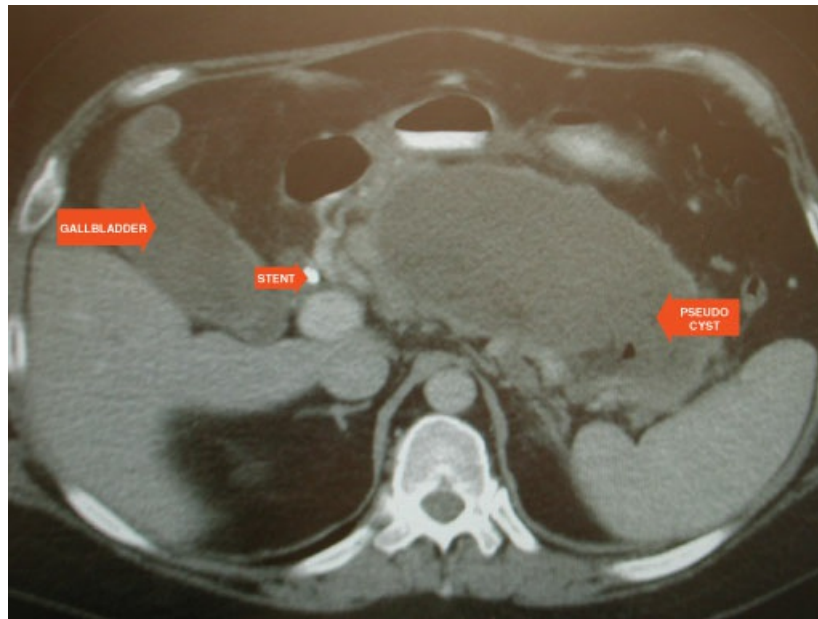

Figure 17-8 Computed tomography scan demonstrating a large pancreatic pseudocyst. The wall of the pseudocyst is enhancing and thickened. An endostent is also present within the common bile duct because of a stricture that formed in the bile duct as a result of the episode of pancreatitis.

Chronic Pancreatitis

Etiology

Alcohol consumption is related to approximately 70% of cases of chronic pancreatitis. Less common causes include anatomic variations (pancreatic divisum) and certain genetic causes such as cystic fibrosis. It differs from acute pancreatitis in that the glandular damage is no longer reversible and, in fact, is usually progressive. Each recurring episode of pancreatitis contributes to the formation of a scarred, fibrotic gland with an abnormal ductal system that drains poorly and is easily clogged with debris.

Clinical Presentation and Evaluation

The most common symptom of chronic pancreatitis is chronic pain. The pain is usually dull and epigastric in location and radiates to the back. The pain is initially intermittent, but with progression of disease, becomes constant and unrelenting. Any sort of retroperitoneal neoplasm (sarcoma) can also present with similar features. Food often makes pain worse. Self-medication of pain by increased alcohol ingestion and/or narcotic use with drug dependency is common. When 90% of the gland has been damaged or replaced with scar, endocrine and exocrine insufficiencies occur and are manifested by malabsorption, diabetes, and deficiencies in fat-soluble vitamins, causing malnutrition. Oral pancreatic enzyme replacement generally aids in treating steatorrhea.

Unless a pancreatic pseudocyst is palpable, the abdominal exam of these patients tends to be unremarkable. Likewise, laboratory blood studies tend to be normal unless the chronic inflammation has led to biliary duct obstruction, in which case, typical lab values of obstructive jaundice are evident.

Patients with chronic pancreatitis should undergo a variety of imaging studies, depending upon the clinical situation. If the etiology of the disease is not understood, CT, MRCP, and ERCP may play a role in

determining other non-alcohol-related causes. CT usually shows atrophy, inflammation, tumors, fluid collections or pseudocysts, pancreatic ductal dilation, or calcifications (Figure 17-9). MRCP and ERCP may identify pancreas divisum (Figure 17-10), obstructing pancreatic duct stones, or pancreatic ductal strictures. ERCP is an invasive test and carries a small risk of exacerbating pancreatitis or biliary or pancreatic sepsis. ERCP is most sensitive for defining the pancreatic and bile ductal architecture, including the duct size and whether there are strictures, fistulas, or obstruction, all of which is important to know prior to any operative intervention.

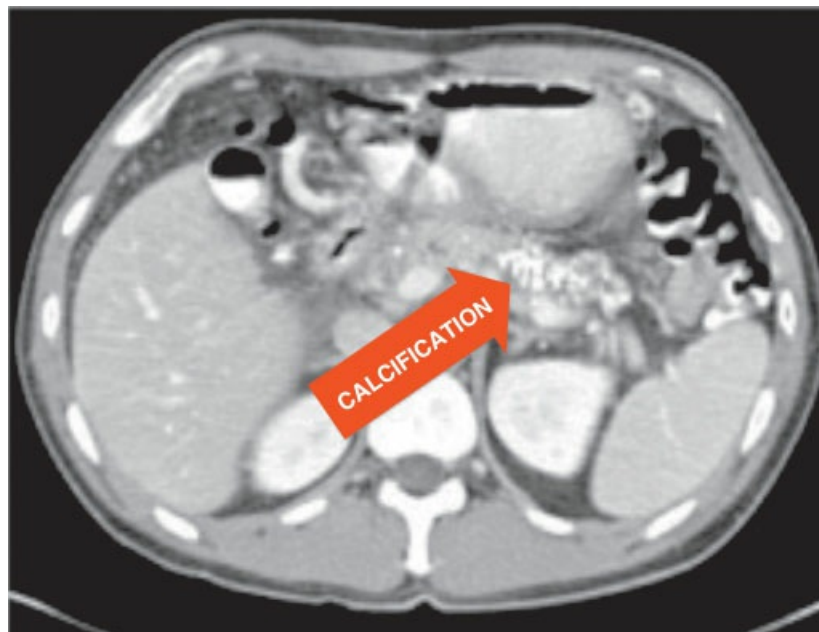

Figure 17-9 Computed tomography scan demonstrating multiple calcifications throughout the body and tail consistent with chronic pancreatitis.



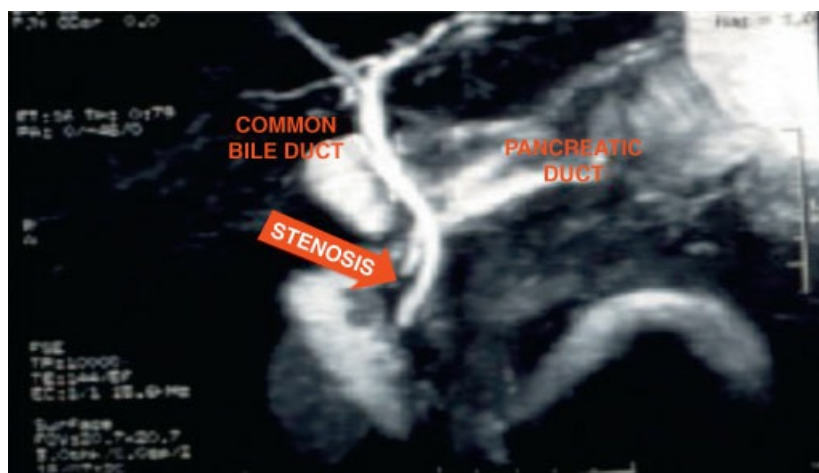

Figure 17-10 Magnetic resonance cholangiopancreatography demonstrating stenosis of the minor duct and a dilated main pancreatic duct.

Treatment

Medical treatment for chronic pancreatitis includes treatment of alcoholism, narcotic dependence, and a low-

fat diabetic diet with pancreatic enzyme replacement to minimize steatorrhea and hyperglycemia. Medical treatment is the mainstay for patients with chronic pancreatitis but rarely resolves the pain. Surgery is indicated for those patients with chronic pain as well as in those with other complications of the disease in which discreet and anatomically correctable abnormalities are identified. Preoperative imaging with CT, ERCP, or MRCP is useful for identifying pancreatic ductal obstructions, strictures, calculi, masses, duct ectasia, pseudocysts, and the surrounding vascular anatomy. CT and MRCP are noninvasive tests, but usually do not show sufficient detail to plan operative intervention. ERCP and/or MRCP are frequently required to outline ductal anatomy when planning any surgical intervention. Occasionally, isolated obstructing lesions within the pancreatic duct or at the level of the ampulla can be managed with endoscopic stenting.

Surgical options for treating chronic pancreatitis fall into two main categories, which include drainage or resectional procedures. Drainage procedures work best on those with a dilated pancreatic duct (>4 mm), whereas resectional procedures are used in patients with nondilated ducts and disease that can be localized to a specific location within the gland. The benefit of drainage procedures includes preserving any remaining functional pancreatic tissue, thereby delaying the onset of both exocrine and endocrine insufficiency. Patients with dilated ducts, including those with segmental ductal obstructions (“chain of lakes”), can undergo internal ductal decompression into a loop of jejunum, which is called a lateral pancreaticojejunostomy (Puestow procedure). This drainage procedure results in approximately 70% of patients achieving lasting pain relief. When the ductal system is not dilated and no focal disease is identified, resectional procedures such as a pancreaticoduodenectomy, distal pancreatectomy, and duodenal-preserving pancreatic head resections (Beger or Frey procedures) are indicated. Total pancreatectomy has been utilized, but is not recommended because of the severe exocrine and endocrine dysfunction that follows. Another option for pain relief in this group may be attempted via splanchnicectomy (neurolysis), which can be done percutaneously, endoscopically, or surgically, but results have been disappointing, with poor long-term durability.

Pancreatic Neoplasms (Excluding Neuroendocrine Tumors)

General Considerations

Pancreatic neoplasms may be malignant, premalignant, or benign, as shown in Table 17-7. Over 90% of pancreatic cancers are adenocarcinomas that originate from the ductal epithelium, with the remainder being islet cell tumors, lymphomas, and metastatic lesions. Benign neoplasms are significantly less common than malignant or premalignant tumors.

TABLE 17-7 Pancreatic Neoplasms Excluding Neuroendocrine Tumors of the Pancreas

Malignant
Adenocarcinoma
Mucinous cystadenocarcinoma
Mucinous noncystic carcinoma
Lymphoma
Metastatic disease
Premalignant
Mucinous adenoma

Mucinous cystic neoplasm
IPMN
Solid pseudopapillary neoplasm (Hamoudi tumor)
Benign Neoplasms
Serous cystadenoma (microcystic adenoma)
Pseudocyst
Simple cyst

IPMN, intraductal papillary mucinous neoplasm.

Pancreatic adenocarcinoma is the fourth most common cause of cancer death in the United States. The principal risk factors include increasing age and cigarette smoking, which doubles the risk of developing pancreatic cancer. The etiologic roles of diabetes, pancreatitis, and alcohol in pancreatic carcinoma are controversial. Approximately 98% of patients diagnosed with pancreatic adenocarcinoma die from their disease despite multimodality treatment. Two-thirds of the cases of pancreatic carcinoma occur in the head of the gland, but they may also be multicentric.

Genetic Mutations Associated with Pancreatic Cancer

Pancreatic cancer has been associated with three main genetic abnormalities: (1) oncogene activation, (2) tumor suppressor gene inactivation, and (3) overexpression of growth factors or their receptors (Table 17-8).

TABLE 17-8 Genetic Mutations Associated with Pancreatic Cancer

Type of Mutation	Name of Gene or Growth Factor
Oncogenes	K-<i>ras</i> (Kirsten rat sarcoma)
Tumor suppressor genes	p53
	p16
	SMAD4/DPC
	DCC
	APC
	DNA mismatch repair
	RB gene
Growth factors	EGF receptor
	HER2, HER3, and HER4 receptors

APC, adenomatous polyposis coli; DCC, deleted in colorectal carcinoma; EGF, epidermal growth factor; HER, human epidermal growth factor; RB, retinoblastoma.

It is now generally believed that pancreatic cancer evolves in a progressive, stepwise fashion, much like that observed in colon cancer. Precursor ductal lesions have been identified, and the stepwise progression toward invasive cancer and metastasis has been related to the accumulated presence of multiple genetic abnormalities. The most commonly expressed, earliest-appearing genetic mutation in malignant pancreatic neoplasms occurs

in the *K-ras* (Kirsten rat sarcoma) oncogene that serves as a growth-promoting oncogene. Other mutations lead to the inactivation of tumor suppressor genes during the later stages of cancer progression and are found almost exclusively in invasive lesions.

The incidence of pancreatic cancer is increased in families with hereditary nonpolyposis colon cancer, familial breast cancer (associated with the *BRCA2* mutation), Peutz-Jeghers syndrome, and the familial atypical multiple mole–melanoma (FAMMM) syndrome. Patients with a paternal relative having pancreatic cancer are at a 75% risk for developing pancreatic cancer.

Clinical Presentation and Evaluation

The signs and symptoms of pancreatic carcinoma relate to the location of the tumor and the tumors' effects on local structures. Periampullary carcinomas, such as those of the duodenum and ampulla of Vater, often present with painless jaundice earlier than those of the head of the pancreas, and hence have a better prognosis. Constant back pain or epigastric pain that radiates to the back without evidence of the patient having jaundice is the classic presentation of a pancreatic cancer located in the body or tail. Being remote from the common bile duct and thereby producing no biliary obstruction, back pain is the usual first complaint of these patients because of tumor cells invading the retroperitoneal nerves of the celiac plexus. This accounts for its very poor prognosis (late presentation). A palpable nontender gallbladder associated with painless jaundice is more commonly associated with malignancy (Courvoisier sign).

The evaluation of jaundiced patients includes serum chemistries. Along with elevation of the total and direct bilirubin, markedly elevated alkaline phosphatase and γ -GGT levels significantly above any slight elevation in transaminase are suggestive of obstructive jaundice.

Liver function studies suggesting obstructive jaundice demand further imaging studies that should begin with ultrasonography. Ultrasound is useful in identifying the general location of the ductal obstruction and possible etiologies, such as choledocholithiasis and cholangiocarcinoma, most commonly located at the confluences of the common hepatic ducts. In patients with a history and physical findings suggestive of a pancreatic neoplasm, CT scans are the best modality for examining the pancreas. CT provides information about the level of the biliary tract obstruction, delineates masses and their relation to vital structures, and identifies liver metastases. A high-quality, contrast-enhanced CT scan is required to preoperatively stage the lesion and to determine tumor resectability as defined by the absence of distant spread of disease, ascites, and lack of involvement of the SMV, PV, SMA, hepatic artery, vena cava, or aorta. Figure 17-11A shows a normal CT scan of the SMV and SMA, vena cava, and aorta. Figure 17-11B shows a CT scan demonstrating an unresectable pancreatic mass involving the SMV–PV junction as seen by contrast, ending abruptly in the splenic vein at the pancreatic mass. MRCP, ERCP, and percutaneous transhepatic cholangiography can also delineate biliary and pancreatic ductal anatomy, and each has its unique indication. A preoperative biopsy of a resectable pancreatic mass is not always indicated because of a high false negative rate, difficulty in establishing the diagnosis, or postprocedural bleeding, all of which can delay resection. The diagnostic algorithm for the evaluation of a pancreatic neoplasm is shown in Figure 17-12.

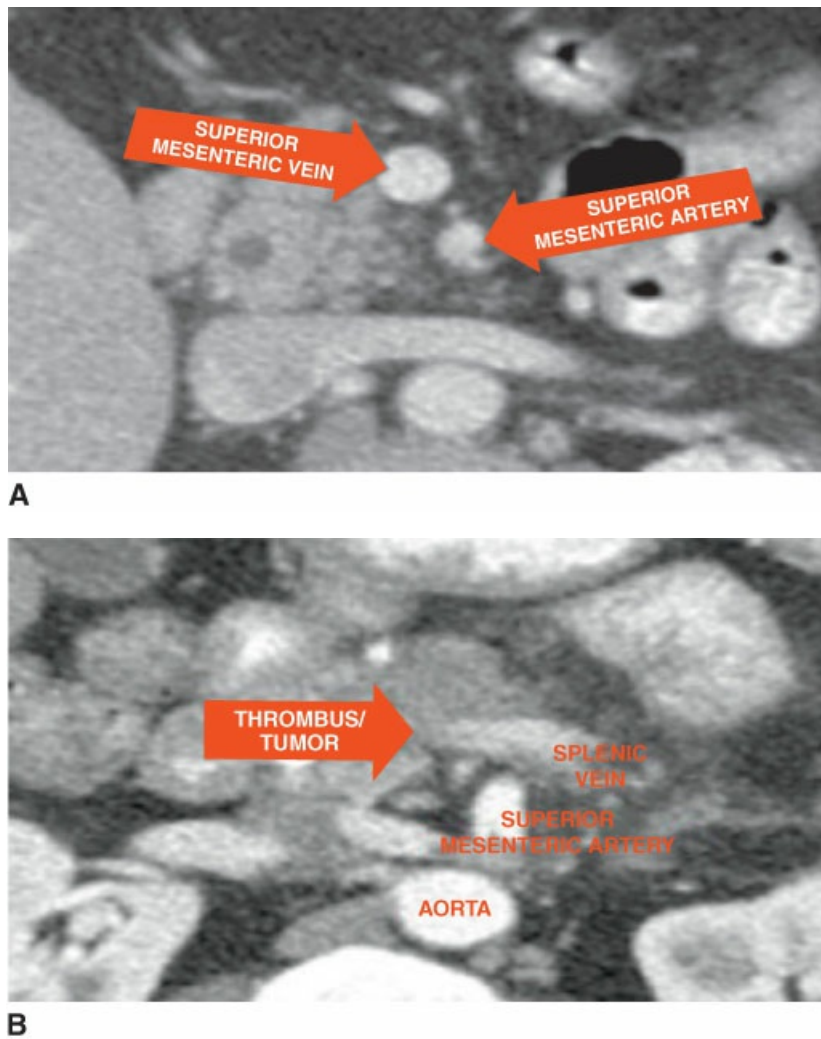

Figure 17-11 **A**, Computed tomography (CT) scan demonstrating a patent portal and superior mesenteric vein (SMV). Neither the superior mesenteric artery nor vein is encroached upon by tumor. **B**, CT scan of an unresectable pancreatic mass secondary to portal-SMV replacement by tumor. An endostent is present in the common bile duct.

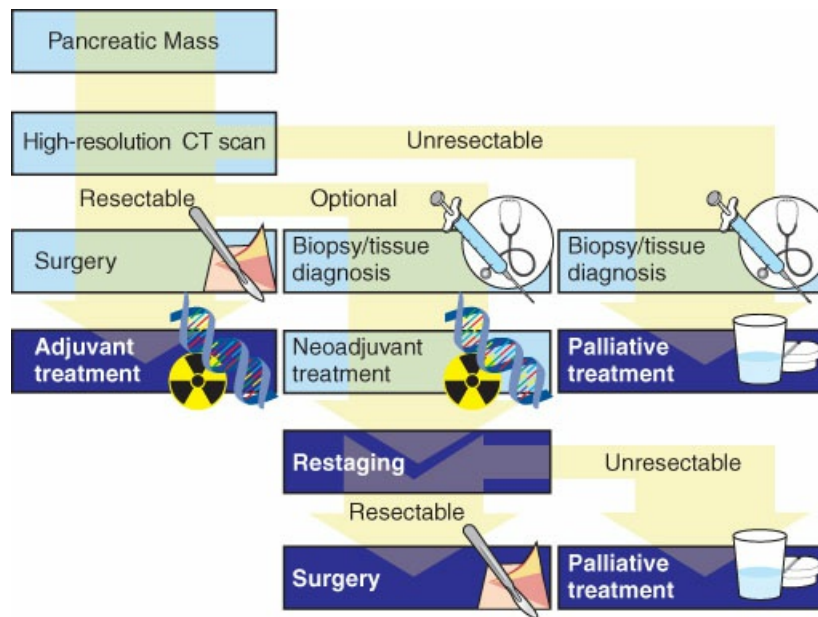

Figure 17-12 Algorithm for the evaluation of a pancreatic mass. CT, computed tomography. (Drawing by Matthew Campbell.)

Treatment

Obstructive jaundice may result in vitamin K–related coagulopathy because of interruption of the enterohepatic circulation and malnutrition, which should be corrected before any major operation. Baseline laboratory studies to evaluate hepatic function and nutritional status include albumin, transferrin, prealbumin, and the prothrombin time. Patients with preoperative studies suggesting resectability should undergo exploration with curative intent if comorbidities permit. Preoperative drainage of the biliary system is not indicated when imaging studies suggest a resectable pancreatic tumor. These preoperative biliary drainage procedures increase the risk of infectious complications after pancreatic resections.

Pancreatic head or periampullary lesions are best approached with pancreaticoduodenectomy (Whipple procedure), whereas body and tail lesions are treated with a distal pancreatectomy that usually includes a splenectomy. Pancreaticoduodenectomy involves resection of the distal common bile duct, duodenum, and head of the pancreas, as seen in Figure 17-13. In the classic Whipple operation, the gastric antrum along with the head of the pancreas and the entire duodenum are removed. Reconstruction includes a choledochojejunostomy, pancreaticojejunostomy, and gastrojejunostomy. Although mortality for the procedure is <5%, complications are common but can usually be managed without reoperation. Complications include leakage from any of the anastomoses, with the highest rate occurring at the pancreaticojejunostomy, which can lead to abscess formation, possible sepsis, or a pancreatic fistula. Anastomotic leakage or disruption is usually managed by drainage and provision of nutrition. Other risks of the procedure include delayed gastric emptying, leak from the other anastomoses, and diabetes. Minimally invasive methods of pancreaticoduodenectomy involving laparoscopic or robotic approaches are being developed.

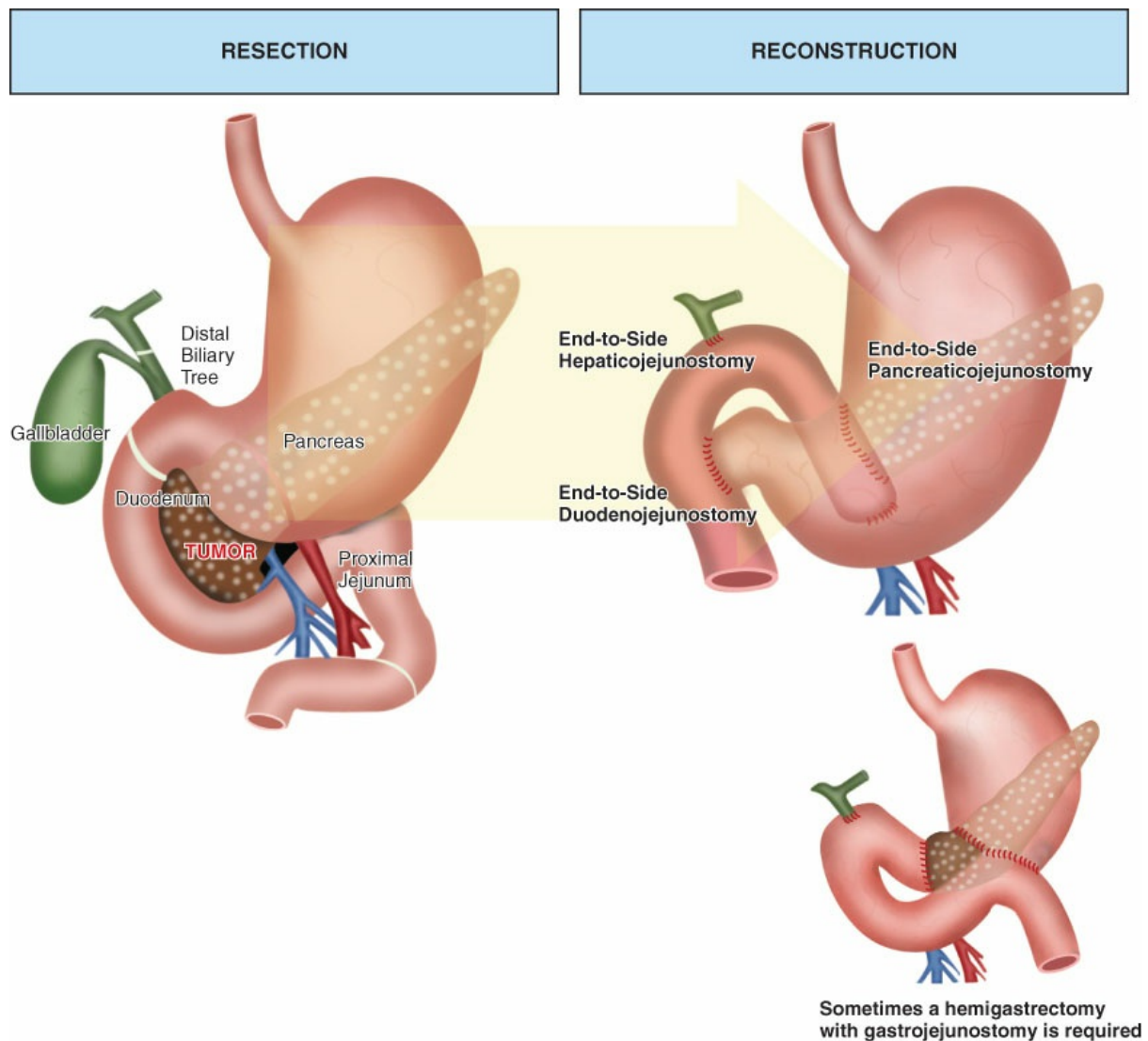

Figure 17-13 Pancreaticoduodenectomy. The resection is shown on the left, and the right demonstrates the reconstruction with a pancreaticojejunostomy, choledochojejunostomy, and a duodenojejunostomy above or gastrojejunostomy below. The first upper reconstruction is used for pylorus-preserving pancreaticoduodenectomies, and the bottom is used when a hemigastrectomy is required. (Drawing by Matthew Campbell.)

Laparoscopy is sometimes done prior to celiotomy to search for metastatic disease not visualized by preoperative imaging studies. If unresectable disease is found at the time of exploration, a palliative biliary bypass is typically done. Gastric outlet obstruction (early satiety, bloating, and emesis of undigested nonbilious gastric contents) develops in approximately 10% of patients with unresectable pancreatic cancer and requires a palliative gastrojejunostomy. Back pain can be improved with a celiac axis neurolysis. For those patients found to have unresectable disease during preoperative evaluations, palliation of pruritus due to the hyperbilirubinemia can usually be achieved by endoscopically stenting the biliary tract.

Prognosis

Most pancreatic cancer patients present with unresectable disease and have a median survival of approximately 6 months, even with chemotherapy. Surgical resection extends life to approximately 19 months if negative margins are obtained and adjuvant chemoradiation is tolerated. These patients, however, usually still die from this disease, with perhaps 20% surviving 5 years. Poor prognostic indicators include lymph node metastasis, tumor size >3 cm, and perineural invasion.

Adjuvant and Neoadjuvant Treatment for Pancreatic Cancer

Pancreatic cancer has a low rate of resectability, a high rate of recurrence after surgical resection, and poor long-term survival rates presumably because of the presence of micrometastatic disease after surgical resection. Because of these facts, effort has been directed toward developing neoadjuvant and adjuvant therapies to improve survival. Neoadjuvant therapy is treatment given to patients preoperatively in attempts to improve the rates of curative resection and survival. Presently, studies are underway to see if neoadjuvant therapies prove efficacious in converting marginally resectable lesions (those tumors abutting the SMA or partially encasing the SMV) into resectable ones. Proponents hypothesize that neoadjuvant therapy reduces the chance of leaving behind microscopic or gross disease at the time of resection. Neoadjuvant regimens also allow the delivery of radiation to well-oxygenated cancer cells and avoid delays in chemotherapy administration due to complications after resection. A tissue diagnosis is mandatory before neoadjuvant therapy is initiated, and endoscopic ultrasound (EUS) with biopsy helps provide this information. Palliation of pruritus due to hyperbilirubinemia can usually be achieved by endoscopically stenting the biliary tract while the patient receives this neoadjuvant treatment. Until large randomized trials comparing neoadjuvant therapy to adjuvant therapy or to resection alone are done, the utility of neoadjuvant therapy in pancreatic cancer is still unclear.

Adjuvant strategies include the use of both systemic chemotherapy and chemoradiation under the assumption that chemoradiation and chemotherapy were better than surgery alone. A recent Mayo Clinic study has also shown a survival benefit with the addition of chemoradiation therapy (radiation to the area of the pancreatic resection combined with intravenous gemcitabine, or 5-fluorouracil and leucovorin) after an R0 resection. In contrast, there have been two recent randomized trials from Europe that have supported the use of systemic chemotherapy alone in the adjuvant setting. The large multi-institutional ESPAC-1 trial suggested that chemotherapy was beneficial but that chemoradiation was not. Similarly, the CONKO-1 trial showed a clear benefit for adjuvant systemic chemotherapy (gemcitabine) when compared with resection alone. Continued large trials are needed to resolve these differences.

Pancreatic Endocrine Tumors

Pancreatic neuroendocrine tumors (pNETs) are known by a variety of synonyms, including pancreatic islet cell tumors and pancreatic neuroendocrine neoplasms. There is no gender predilection and pNETs may occur at any age, with the peak incidence occurring between the ages of 30 and 60 years. pNETs are much less common than pancreatic adenocarcinoma and comprise approximately 7% of all pancreatic malignancies.

pNETs are categorized as functional or nonfunctional, depending on whether they are associated with a clinical syndrome secondary to peptide secretion (Table 17-9). Approximately 50% of pNETs are nonfunctional. Although nonfunctional pNETs may secrete peptides, such as PP, CgA, neurotensin, or ghrelin, these increased hormone outputs are not associated with a clinically recognizable syndrome. Most

pNETs occur sporadically, and symptomatology is directly related to predominant hormone production by the pNET. Following CT or positron emission tomography (PET) scan identification of these lesions, treatment involves pancreatic resection for all these pNETs. Metastatic disease is often identified with octreotide scans.

TABLE 17-9 Pancreatic Neuroendocrine Tumors

Benign (Majority)
Insulinoma
Malignant (Majority)
Gastrinoma
Glucagonoma
Somatostatinoma
VIPoma
PPoma
Nonfunctional islet cell

PP, pancreatic polypeptide; VIP, vasoactive intestinal polypeptide.

Insulinoma

Insulinomas compromise 20% to 30% of all pNETs and are the most common functional pNETs. The majority (85% to 90%) are benign, whereas the majority (60%) of all other pNETs are malignant. Most insulinomas are solitary and <2 cm in diameter, and about 75% are located in the body and tail of the pancreas, whereas the majority of all other functional pNETs are located in the head of the pancreas. About 10% of patients with an insulinoma have the MEN1 syndrome.

Insulin hypersecretion causes hypoglycemia that is manifested by sweating, hunger, weakness, anxiety, irritability, headaches, blurry vision, incoherence, confusion, personality changes, amnesia, psychosis, peripheral distal neuropathy, palpitations, diaphoresis, tremors, seizure, and coma. Patients eat frequent meals with a high sugar content and often gain weight attempting to prevent hypoglycemic symptoms. These patients are also frequently diagnosed with psychiatric conditions or epilepsy prior to the correct diagnosis because of the vagueness of their symptoms and erratic behavior often observed. On the contrary, factitious hypoglycemia due to self-injection of insulin is always in the differential early in the diagnostic process.

Diagnosis is confirmed during a monitored 72-hour fast and thin-cut enhanced CT scan of the pancreas. Whipple's triad ([1] symptoms of hypoglycemia, [2] a low blood glucose level [40 to 50 mg/dL], and [3] relief of symptoms following the intravenous administration of glucose) is suggestive of insulinoma. There are, however, six diagnostic criteria of insulinoma, which include a documented blood glucose ≤ 45 mg/dL, concomitant serum insulin levels ≥ 36 μ U/L, plasma/serum C-peptide levels ≥ 200 pmol/L, serum proinsulin levels ≥ 5 pmol/L, serum β -hydroxybutyrate levels ≤ 2.7 mmol/L, and the absence of sulfonylurea in the plasma and/or urine. When results are indeterminate, a secretin injection test may help make the diagnosis. Normally, secretin stimulates the release of insulin from β -cells, but insulinomas do not release insulin in response to secretin and also inhibit the normal response of β -cells to secretin. Thus, patients with insulinomas do not increase insulin production in response to secretin. When small and remote from the main pancreatic duct, certain insulinomas maybe enucleated. When larger and adjacent to the pancreatic duct, formal

pancreatectomy is indicated. For patients with unresectable or metastatic disease, diazoxide or streptozotocin can be used.

Gastrinoma

Zollinger and Ellison initially identified gastrinomas, which account for approximately 20% of the functional pNETs. Three-quarters occur sporadically and one-fourth occur as part of the MEN1 syndrome. In those patients with the MEN1 syndrome, gastrinomas are the most common functional islet cell tumor. Many gastrinomas are not found in the pancreas, with over 50% being located within the duodenal wall. Between 60% and 90% are found within the gastrinoma triangle (Figure 17-14) defined by the junction of the common bile and cystic ducts, the neck and body of the pancreas, and the second and third portion of the duodenum.

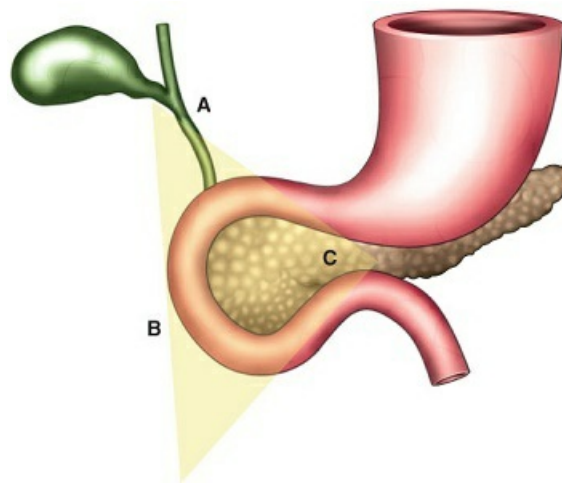

Figure 17-14 The gastrinoma triangle. Approximately 90% of gastrinomas are located within the region bounded by the confluence of the cystic and common bile duct (A), the junction of the second and third portions of the duodenum (B), and the junction of the neck and body of the pancreas (C). (Drawing by Matthew Campbell.)

Gastrinomas are multicentric in half of the cases and tend to metastasize to lymph nodes and the liver (50%). Gastric acid hypersecretion is responsible for the majority of symptoms, including intractable abdominal pain, severe esophagitis, and persistent diarrhea, which occur as a result of small bowel mucosal injury, inactivation of lipase, and precipitation of bile salts. Thus, when gastric acid secretion is controlled, symptoms resolve regardless of the gastrin level.

The diagnosis should be considered in all patients with peptic ulcers and diarrhea, when peptic ulcers are identified by esophagogastroduodenoscopy (EGD) in unusual locations, and in patients who develop recurrent peptic ulcers that are resistant to treatment. A fasting serum gastrin level should also be measured in patients requiring gastric surgery for peptic ulcer disease. Gastrin levels $>1,000$ pg/mL in a patient with a gastric pH of <2 is diagnostic. Two-thirds of gastrinoma patients, however, have gastrin levels $<1,000$ pg/mL and require additional information. In this group, an elevated fasting gastrin level >200 pg/mL and a positive secretin stimulation test as defined by a >200 pg/mL increase in gastrin after injection of secretin is diagnostic. (Note that secretin normally causes a decrease in gastrin level.) All patients found to have a gastrinoma must have a serum calcium level drawn to rule out MEN1 syndrome.

Gastrin levels may also be elevated for a variety of reasons besides a gastrinoma, and prior to making the diagnosis of gastrinoma, these conditions should be considered in the differential diagnosis for any patient with an elevated gastrin level. Hypergastrinemic states include patients with pernicious anemia or atrophic gastritis, chronic renal failure, the use of proton-pump inhibitors, *Helicobacter pylori* infection, and postvagotomy syndromes, G-cell hyperplasia, retained antrum, short bowel syndrome, chronic renal failure, and gastric outlet obstruction.

Glucagonoma

Glucagonomas arise from pancreatic α cells. They are more commonly located in the body or tail of the gland. Patients usually present with large lesions and metastatic disease. Symptoms include mild glucose intolerance and in over half of the cases necrolytic migratory erythema, which is a characteristic skin rash. Patients develop frequent deep vein thromboses, thrombophlebitis, weight loss, anemia, cachexia, and psychiatric disorders. A serum glucagon level of 500 to 1,000 pg/mL is diagnostic. Octreotide provides symptomatic relief for those with frequently discovered metastatic disease.

VIPoma

VIPomas cause watery diarrhea, hypokalemia, and hypochlorhydria. This triad is called WDHA syndrome, watery diarrhea syndrome, pancreatic cholera syndrome, endocrine cholera, or Verner-Morrison syndrome. The diarrhea is chronic, unresponsive to medical management, large in volume (6 to 8 L/day), and present despite fasting. Patients experience dehydration, weight loss, and metabolic acidosis. VIP also inhibits gastric acid output, stimulates bone resorption, glycogenolysis, and vasodilatation, which can cause hypochlorhydria, hypercalcemia, hyperglycemia, and flushing. A serum VIP level >75 to 150 pg/mL is diagnostic. Octreotide helps control the diarrhea in those patients with metastatic disease.

Somatostatinoma

Somatostatinomas may arise in the pancreas, ampulla, duodenum, jejunum, cystic duct, or rectum. Somatostatin inhibits the production of a variety of hormones, including growth hormone, gastrin, insulin, and glucagon. Somatostatin also inhibits intestinal absorption, gastrointestinal motility, and gallbladder contraction. Patients can present in a variety of manners and may develop diabetes, gallstones, and diarrhea with steatorrhea that results in hypochlorhydria. Most patients' symptoms are nonspecific and include pain, weight loss, and a change in bowel habits. Somatostatinomas are usually located in the pancreatic head (60%) and are large solitary lesions at the time of diagnosis (>5 cm, range 0.5 to 10 cm), and up to 90% are malignant. Because of their size and malignant nature, enucleation is not indicated here; rather, resection should be performed. A fasting somatostatin level >160 pg/mL and a pancreatic or duodenal mass is diagnostic.

Evaluation

All patients with pNETs should undergo a CT or a magnetic resonance imaging (MRI) for localization, determination of resectability, and evaluation for metastatic disease. Functional tumors often present earlier than nonfunctional tumors because of their clinical symptoms of excess hormone production and hence are typically smaller in size and can be more difficult to image. Radiographically, most pNETs look like solid

hypervascular lesions. Malignancy is suggested by imaging findings of calcifications, necrosis, and invasion of retroperitoneal structures. EUS may help identify small pancreatic lesions.

When an insulinoma is suspected and CT, MRI, and EUS are unable to localize the lesion, selective arterial calcium stimulation and hepatic venous sampling (ASVS) can be utilized. Insulinoma cells increase the secretion of insulin in response to calcium. Calcium gluconate is injected separately into the gastroduodenal, mid and proximal splenic, and superior mesenteric arteries, whereas insulin levels are obtained from the right hepatic vein. Depending on the location of selective arterial calcium injection, the finding of an elevated hepatic vein insulin level would suggest that the insulinoma is located in the pancreatic tissue where the calcium was intra-arterially infused. It does not actually demonstrate the insulinoma but allows for surgery to be targeted to a specific area of the pancreas in need of resection. Intraoperative ultrasound can also be helpful in combination with ASVS in identifying the lesion.

Somatostatin scintigraphy (octreoscan) should also be done for all pNETs except for insulinoma because it is not readily detected with a sensitivity of <50%. Octreoscan is also very useful for evaluating metastatic pNETs. PET may also be complementary to octreoscan. If these localizing studies fail to identify the location of a gastrinoma, the selective arterial secretagogue injection test with the arterial injection of calcium or secretin can be used similarly to the ASVS test with measurement of gastrin levels in venous tributaries to localize the gastrinoma to a specific area in the patient.

Treatment

Curative treatment of pNETs requires complete surgical extirpation of the primary and all metastatic disease. Resection should not be undertaken if extra-abdominal or bony metastases are identified. Overall survival is significantly better than with adenocarcinoma, and long-term survival with metastatic disease is possible for patients with these slow-growing tumors. Surgical debulking procedures for liver metastases are also appropriate if at least 90% of the disease can be extirpated.

The symptoms of pNETs should be controlled preoperatively using somatostatin analogues and proton-pump inhibitors. Surgery for small gastrinomas can be aided by intraoperative duodenoscopy with transillumination, seeing that a large number of these are located within the duodenal wall. Pancreatic head lesions are best treated by pancreaticoduodenectomy, whereas body or tail lesions are best treated with distal pancreatectomy. Metastases should be resected if possible at least to help control the systemic effects of excess hormone production.

Nonoperative palliative treatment includes symptom control and ablative modalities including radiofrequency ablation, cryotherapy, hepatic artery embolization, and chemoembolization using cisplatin and doxorubicin, or combinations of these with systemic chemotherapeutic agents.

Somatostatin analogues can control symptoms in almost 100% of patients. These analogues are well tolerated and may briefly stabilize disease progression, but do not prolong survival. Chemotherapy with streptozocin, 5-FU, and doxorubicin can be used as salvage therapy for malignant insulinomas, but has poor efficacy and significant toxicity.

Staging and Prognosis

The malignant potential and staging of pNETs are determined by a number of features such as the tumor's cytologic and histologic characteristics, mitotic index, nuclear pleomorphism, the Ki-67 Index along capsular

extension, focal vascular invasion, and tumor invasion into adjacent organs or overt metastatic disease. In 2004, the World Health Organization developed a classification system placing for PETs and placed them into three risk groups (Table 17-10) on the basis of these histologic criteria. This staging system is useful for determining prognosis.

TABLE 17-10 Classification of Neuroendocrine Tumors of the Pancreas

1. Well-differentiated neuroendocrine tumor
 - Benign: confined to pancreas, <2 cm in size, nonangioinvasive, ≤ 2 mitoses/HPF, and $\leq 2\%$ Ki-67-positive cells
 - Functioning insulinoma
 - Nonfunctioning
 - Benign or low-grade malignant (uncertain malignant potential): confined to pancreas, ≥ 2 cm in size, > 2 mitoses/HPF, $> 2\%$ Ki-67-positive cells, or angioinvasive
 - Functioning: gastrinoma, insulinoma, VIPoma, glucagonoma, somatostatinoma, or ectopic hormonal syndrome
 - Nonfunctioning
2. Well-differentiated neuroendocrine carcinoma
 - Low-grade malignant: invasion of adjacent organs and/or metastases
 - Functioning: gastrinoma, insulinoma, glucagonoma, VIPomas, somatostatinoma, or ectopic hormonal syndrome
 - Nonfunctioning
3. Poorly differentiated neuroendocrine carcinoma
 - High-grade malignant

VIP, vasoactive intestinal polypeptide.

From DeLellis L, Heitz PU, Eng C, eds. Tumors of the endocrine pancreas. In: DeLellis L, Heitz PU, Eng C, eds. Pathology and Genetics: Tumors of the endocrine organs, WHO Classification of Tumors. Lyon, France: IARC Press; 2004:175–208 (Table 71). Used with permission.

Pancreatic Cystic Lesions

Although ductal adenocarcinoma is the most common neoplasm, an increasing number of pancreatic cystic lesions are being identified on CT scans of the abdomen. In addition to pseudocysts, which were discussed previously, these include both benign and malignant pancreatic cyst tumors, as outlined in Table 17-11. Each of these may be asymptomatic and incidentally discovered on CT scans. When symptomatic, each of these lesions can cause abdominal pain, nausea, vomiting, weight loss, jaundice, or gastric outlet obstruction. Differentiating these lesions from each other can be difficult, but it is important because the management of each varies. Often, the CT scan characteristics provide precise diagnostic help but, on occasion, EGD-directed ultrasonography with fluid aspiration and wall biopsy are required to arrive at the exact final diagnosis (Table 17-11). Serous cystadenomas are benign and do not need formal resection. Although very rare, when identified, serous cystadenocarcinomas should be resected. The mucinous cystic neoplasms are almost seen only in middle-aged women, are frequently symptomatic and, unlike the other cystic lesions, contain ovarian stroma on histology. Forty percent are invasive malignancies at the time of diagnosis and are most commonly located in the body and tail of the pancreas. These lesions should be resected. Intraductal papillary mucinous neoplasms (IPMNs) are a type of mucinous neoplasm of the pancreas that does not contain ovarian stroma. More commonly seen in men, IPMNs generally involve either the main pancreatic duct or side branch ducts. Main-duct involvement, suggested by main-duct dilation > 5 mm, is much more commonly found to be malignant and invasive than small-duct IPMNs. Nearly all main-duct IPMNs should be resected. Branch-

duct IPMNs should be observed with serial CT scans unless symptomatic, >3 cm in size, or are found to have worrisome features CT scans (nodules) or cytology.

TABLE 17-11 Pancreatic Cystic Lesions: Differentiation Based on EGD U/S Cyst Fluid Aspiration and Biopsy

Pancreatic Cystic Lesion	Cyst Fluid Analysis	Pathology
Serous cystadenoma	Serous cystadenoma	No mitoses
Serous cystadenocarcinoma	Low amylase, CEA, and 19-9	+mitoses
Mucinous cystadenoma	High CEA, 19-9	No mitoses, +ovarian stroma
Mucinous cystadenocarcinoma	Higher CEA, 19-9	+mitoses, +ovarian stroma
IPMN	High CEA	Dysplasia, no ovarian stroma

EGD, esophagogastroduodenoscopy; IPMN, intraductal papillary mucinous neoplasm.

SUGGESTED READINGS

- Banks PA, Bollen TL, Dervenis C, et al. Classification of acute pancreatitis—2012: revision of the Atlanta Classification and definitions by international consensus. *Gut*. 2013;62(1):102–111.
- Karakas Y, Lacin S, Yalcin S. Recent advances in the management of pancreatic adenocarcinoma. *Expert Rev Anticancer Ther*. 2018;18(1):51–62.
- Lewis A, Li D, Williams J, et al. Pancreatic neuroendocrine tumors: state-of-the-art diagnosis and management. *Oncology*. 2017;31(10):e1–e12.
- Parekh D, Natarajan S. Surgical management of chronic pancreatitis. *Indian J Surg*. 2015;77(5):453–469.
- Working Group IAP/APA Acute Pancreatitis Guidelines. IAP/APA evidence based guidelines for the management of acute pancreatitis. *Pancreatology*. 2013;13:e1–e15.

Sample Questions

Questions

Choose the best answer for each question.

1. A 20-year-old man comes to the emergency department with severe epigastric pain. He has a history of postprandial right upper quadrant discomfort and fatty food intolerance. He has otherwise been healthy. He does not smoke or drink alcohol. He takes no medications. His vital signs are a temperature of 37°C, a blood pressure (BP) of 130/80 mm Hg, a pulse of 110/minute, and respirations of 18/minute. He has severe epigastric tenderness with guarding. There is no scleral icterus. An ultrasound shows gallstones. The bile ducts are not dilated. Laboratory studies show the following:
Lipase: 20,000 U/L
Amylase: 800 U/L

Total bilirubin: 0.9 mg/dL

Alkaline phosphatase: 20 mg/dL

Which of the following should be part of his treatment plan?

- A. Foley catheter and diuretics to maintain urine output greater than 40 mL/hour
 - B. Exploratory laparotomy to evaluate acute abdomen findings
 - C. Immediate ERCP
 - D. Supportive treatment and cholecystectomy prior to discharge
 - E. MRCP
- 2. A 50-year-old woman has severe gallstone pancreatitis. She is receiving IV fluid and is receiving nothing by mouth in an effort to slow pancreatic secretions to reduce the amount of active pancreatic enzymes leaking into the disrupted glandular tissue. Which of the following enzymes is produced by the pancreas and secreted in its active form?
 - A. Amylase
 - B. Trypsin
 - C. Chymotrypsin
 - D. CCK
 - E. Gastrin
- 3. A 42-year-old man comes to the emergency department with severe abdominal pain. He takes no medications. He drinks a quart of vodka daily and smokes one to two packs of cigarettes daily. His temperature is 38°C, his BP is 110/90, his pulse is 20/minute, and his respirations are 24/minute. He has severe epigastric tenderness. Which of the following variables is included in Ranson criteria *on admission* to predict the severity of this patient's illness?
 - A. Calcium
 - B. Arterial PO₂
 - C. WBC
 - D. Base deficit
 - E. Total bilirubin
- 4. 70-year-old woman is brought to the clinic by her family because of jaundice. She has also had a 20-lb weight loss over the past few months and has recently noticed very dark urine and light-colored stools. She does not have any pain. She is thin. There is a nontender, globular mass in the right upper quadrant. An ultrasound shows dilated intrahepatic and extrahepatic bile ducts with a dilated pancreatic duct and a mass in the head of the pancreas. Mutations in which of the following is most likely associated with this patient's diagnosis?
 - A. p53
 - B. p16
 - C. K-ras
 - D. DNA mismatch repair
 - E. Retinoblastoma gene

5. A 66-year-old man presented to the clinic with painless jaundice. Further evaluation with CT imaging and EUS showed a small resectable tumor in the head of the pancreas with no evidence of metastatic disease. EUS-guided biopsy confirmed the diagnosis of pancreatic adenocarcinoma. Pancreaticoduodenectomy is planned. Which of the following statements regarding the role of adjuvant or neoadjuvant therapy for this patient is true?
- A. Adjuvant and neoadjuvant strategies can include radiation and/or chemotherapy.
 - B. There is no role for chemotherapy in the adjuvant or neoadjuvant setting.
 - C. Neoadjuvant strategies are the standard of care for patients with pancreatic cancer.
 - D. The use of neoadjuvant and adjuvant strategies is usually not indicated because of the low recurrence rates in patients with resected disease.
 - E. Neoadjuvant therapy is given postoperatively.

Answers and Explanations

1. Answer: D

X-rays are needed only to rule out a perforated peptic ulcer, which can present with hyperamylasemia. However, immediate laparotomy is not indicated at this time, with a diagnosis of uncomplicated gallstone pancreatitis. IV fluids are necessary to maintain perfusion as indicated by adequate urine output. MRCP is unnecessary and ERCP may be detrimental in cases without suspicion of impacted common bile duct stone, such as a dilated common bile duct or elevated hepatic enzymes. Cholecystectomy should be done as soon as the pancreatitis resolves, in order to prevent the next attack. For more information on this topic, please see the section on Surgical under the subheading Acute Pancreatitis.

2. Answer: A

The pancreas secretes a variety of digestive enzymes, including amylases, lipases, and proteases. The majority of enzymes, including trypsin and chymotrypsin, are secreted in their inactive form (trypsinogen and chymotrypsinogen). Amylase is secreted in its active form. CCK is secreted by the duodenum and leads to the secretion of several pancreatic enzymes, whereas gastrin is a hormone primarily produced in the antrum. For more information on this topic, please see the section on Exocrine.

3. Answer: C

Ranson criteria is one of the grading systems for the severity of pancreatitis that relies on clinical and laboratory values on admission and during the initial 48 hours. It is predictive of later complications of respiratory failure, infection, sepsis, multiorgan failure, etc. On admission, the criteria include age, WBC, serum glucose, serum lactate dehydrogenase, and serum glutamic oxaloacetic transaminase. Arterial PO₂, calcium, and base deficit are three of six criteria measured during the initial 48 hours. Total bilirubin, although often measured, is not part of the criteria. For more information on this topic, please see the section on Prognosis under the subheading Acute Pancreatitis.

4. Answer: C

The most commonly expressed genetic mutation in pancreatic cancer occurs in the *K-ras* oncogene. It is

present in at least 75% of pancreatic carcinomas. Mutations in the p53 tumor suppressor gene are the second most common mutation in pancreatic cancer and the most common genetic event in all human cancers. Mutations in other genes including p16, the retinoblastoma gene, and in the DNA mismatch repair genes also occur but are less common. For more information on this topic, please see the section on Genetic Mutations Associated with Pancreatic Cancer.

5. Answer: A

Unfortunately, even after successful surgical resection, the majority of patients with pancreatic cancer will develop recurrence of their disease—both locally and systemically. Because of the high recurrence rates, efforts aimed at developing adjuvant and neoadjuvant strategies have been pursued. Treatment can consist of either chemotherapy alone or with radiation. Treatment can be given preoperatively (neoadjuvant) or postoperatively (adjuvant). For more information on this topic, please see the section on Adjuvant and Neoadjuvant Treatment for Pancreatic Cancer.

Breast

Ted A. James and Laura Vick

Familiarity with evaluation of the breast and an understanding of breast disease are critically important for primary care physicians and surgeons. This chapter focuses on the evaluation of the patient who is undergoing routine screening as well as the patient who has a breast complaint. Breast surveillance and the appropriate treatment of breast problems have become prominent aspects of health care for women, because breast cancer is common, often curable, and almost always treatable. Among women in the United States in 2017, there were an estimated 252,710 new cases of invasive breast cancer, 63,410 new cases of breast carcinoma *in situ*, and 40,610 breast cancer deaths (Breast Cancer Facts and Figures, American Cancer Society). The rate of breast cancer in women has shown a slow but steady rise over the past 25 years; presently, it is estimated that women in the United States have a one in eight (or about 12%) lifetime risk of developing breast cancer. The survival rate of breast cancer has increased steadily over the past several decades, and is thought to reflect earlier diagnosis and improvements in systemic therapy.

ANATOMY

The breast is a heterogeneous structure consisting of skin, subcutaneous tissue, parenchyma, and stroma. Contained within this architecture are glandular, ductal, and connective tissues, as well as blood vessels, nerves, and a rich lymphatic system. The breast parenchyma is divided into 15 to 20 segments that converge at the nipple in a radial pattern. Collecting ducts drain each segment into terminal lactiferous sinuses in the subareolar space. Each segment or lobe is further subdivided into 20 to 40 lobules, which are further divided into 10 to 100 alveoli or tubulosaccular secretory units. The upper outer quadrant of the breast contains a greater amount of glandular tissue.

The breast may extend from the clavicle superiorly to the sixth rib inferiorly and from the midsternal line medially into the axilla laterally (Figure 18-1). Breast tissue often extends into the anterior axillary fold known as the tail of Spence. The breast is located within the superficial fascia of the anterior thoracic wall continuous with the superficial abdominal fascia (Camper's). It rests on the deep posterior fascia overlying the muscles of the pectoralis major, serratus anterior, external oblique, and the rectus sheath. Cooper's ligaments are fibrous bands connecting the deep to superficial layers and provide a suspensory function to the breast. Skin dimpling, produced by retraction of Cooper's ligaments, may be associated with underlying malignancy.

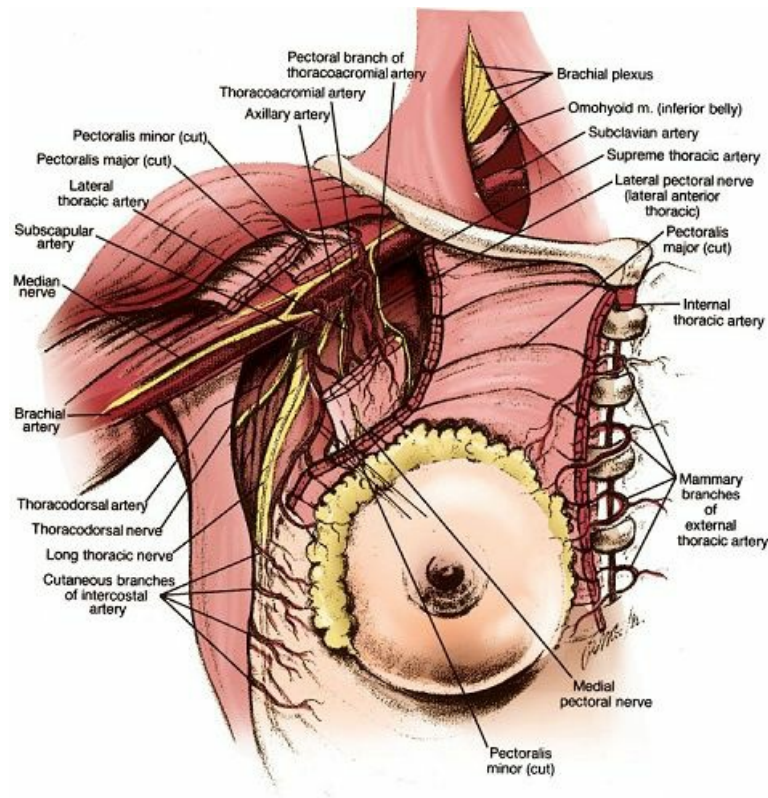

Figure 18-1 Normal breast anatomy showing vascular and neural origins.

The nipple contains numerous sensory nerves as well as sebaceous and apocrine sweat glands. The areola is a pigmented dermal region surrounding the nipple containing sebaceous glands (Montgomery glands).

The breast is a well-vascularized organ and derives its main blood supply from perforating branches of the internal mammary and lateral thoracic arteries. Additional supply is provided from pectoral branches of the thoracoacromial artery and branches of the intercostal, subscapular, and thoracodorsal arteries. The axillary, subclavian, and intercostal veins receive venous drainage from the breast. Lymphatics of the breast are confluent with subepithelial lymphatics over the surface of the body and ultimately communicate with the subdermal lymphatic vessels and subareolar lymphatic plexus of Sappey (Figure 18-2). Lymph flows from the superficial lymphatics into the deep subcutaneous and perilobular lymphatics. The vast majority of lymphatic flow goes to the axilla, with only a minor portion directed to the internal mammary chain.

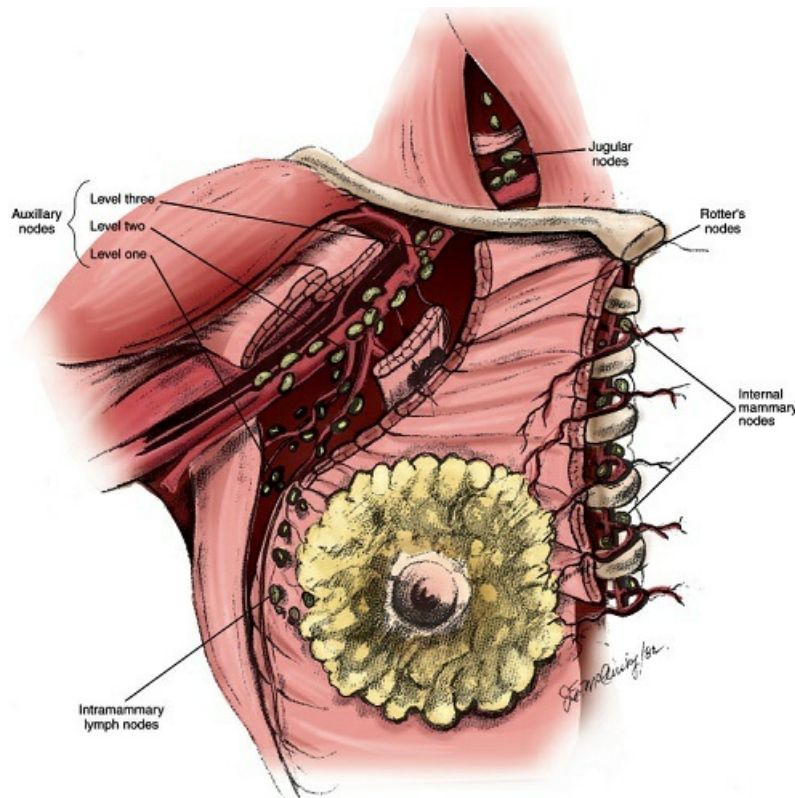

Figure 18-2 Lymphatic drainage of the breast.

The concept of lymphatic flow from the breast to axilla forms the basis for sentinel lymph node biopsy. Following injection into the breast of a radioactive tracer and/or blue dye, lymphatic drainage of the breast is thought to follow an orderly pattern, so that drainage is first to the sentinel lymph node and subsequently to the nonsentinel lymph nodes. Consequently, if the sentinel lymph node is negative for malignant cells, involvement of any other node is rare and axillary dissection can be avoided.

The axilla is a pyramidal-shaped region located between the upper extremity and thorax. It contains a rich complex of neurovascular and lymphatic structures within a layer of dense connective tissue known as the “axillary sheath.” Contained within the axilla are two motor branches of the brachial plexus, the long thoracic and thoracodorsal nerves. The long thoracic, thoracodorsal, and intercostobrachial nerves are intimately associated anatomically with the breast and the axillary space. The long thoracic nerve courses vertically along the superficial surface of the serratus anterior muscle in the axilla. It provides motor innervation to the serratus anterior muscle, which abducts and laterally rotates the scapula and holds it against the chest wall. Injury to this nerve, which can occur during mastectomy or axillary dissection, results in a winged scapula. The loss of the serratus anterior muscle holding the scapula against the posterior chest wall results in a limiting of overhead elevation of the arm above the shoulder. The thoracodorsal nerve, which is located posteriorly in the axillary space, innervates the latissimus dorsi muscle, which adducts, extends, and medially rotates the arm. This nerve is also potentially at risk during axillary surgery. The medial pectoral nerve, named for its origin from the medial cord of the brachial plexus, most commonly pierces the pectoralis minor en route to the pectoralis major while innervating both. The nerve may pass *lateral* to the pectoralis minor muscle, and for this reason, it is vulnerable to injury during axillary dissection. The intercostobrachial nerves, which are the

lateral cutaneous branches of the first and second intercostal nerves, course across the axillary space to provide cutaneous innervation to the inner aspect of the upper arm and the axilla. Attempts should be made to identify and preserve the intercostobrachial nerves during an axillary dissection; however, it is acceptable to sacrifice these sensory nerves if they are in the direct path of the specimen. Patients will have a resultant loss of sensation or paresthesia at the medial portion of the upper arm, which resolves over time.

PHYSIOLOGY

The female breast is a modified apocrine gland that undergoes considerable structural and physiologic changes during a woman's lifetime. The mammary glands have evolved as a milk-producing organ for breastfeeding children. The paired glands develop along the milk lines. A wide range of congenital abnormalities in breast development exists. Polythelia (accessory nipple) can occur anywhere along the milk line from the axilla to the inguinal region. A more rare condition, polymastia (accessory breast tissue), occurs in the axilla. Congenital absence of the breast is called "amastia," whereas a lack of breast tissue development with perseverance of the nipple is termed "amazia."

The development of the breast from childhood to adulthood has been categorized into the five Tanner phases. Increased hormonal production by the ovary at puberty causes ductal budding and the initial formation of acini, which are proliferations of the terminal ducts lined with secretory cells for milk production. Periductal connective tissue increases in volume elasticity, vascularity, and in the amount of adipose deposition. The synergistic physiologic effect of both estrogen and progesterone result in full maturation of the ductal and lobular components of the breast. With each menstrual cycle, preovulatory estrogen production stimulates proliferation of the breast ductal system. After ovulation, decreased estrogen and progesterone levels cause a decrease in ductal proliferation. In pregnancy, when estrogen and progesterone levels remain relatively high, there is continued hypertrophy and budding of the ductal system, with associated acinar development. The sudden decrease in hormone levels in the postpartum period, associated with prolactin secretion from the pituitary gland, precipitates the onset of lactation. Postmenopausally, in the absence of the hormonal stimulus for cyclic proliferation of the breast ductal system, breast parenchyma is progressively lost and replaced by adipose tissue. The male breast is anatomically composed of the same heterogeneous tissue as the female breast, but it does not undergo cyclic hormonally related changes.

Physiologic gynecomastia occurs in over one-half of adolescent males. For these young patients, the enlarged breasts may be asymmetric and tender secondary to a physiologic excess of plasma estradiol relative to plasma testosterone. This adolescent gynecomastia usually resolves by age 20. In young girls, adolescent or juvenile hypertrophy is a postpubertal persistence of epithelial and stromal growth that can result in very large breasts. Often, this occurs in the absence of any systemic hormonal imbalances. Physiologic gynecomastia is also prevalent in a significant percentage of aging men. This is manifested by either bilateral or unilateral breast enlargement often associated with breast tenderness. This gynecomastia is secondary to a relative hyperestrinism with falling plasma testosterone levels and increasing conversion of androgens to estrogens in peripheral tissues. In the absence of a palpable mass or of significant symptoms, this condition does not require clinical evaluation. A thorough history and careful physical exam will often be all that is required for most asymptomatic patients without features suggestive of possible malignancy. Less frequently, gynecomastia

may be associated with certain drugs or result from pathologic conditions such as hepatic, renal, or endocrine disorders. The treatment of gynecomastia is tailored to etiology and symptoms.

CLINICAL PRESENTATION AND EVALUATION: ASSESSMENT OF BREAST CANCER RISK

A complete medical history, risk assessment, and focused physical examination should be obtained from any woman with breast complaints. Table 18-1 summarizes the essential elements of the history. Risk assessment is useful primarily in women without complaints, because diagnostic and therapeutic approaches in women who do have complaints are determined by the nature of the problem rather than by the level of risk. In other words, complaints should not be disregarded because the risk is low. Many women who develop breast cancer *do not* have significant risk factors.

TABLE 18-1 Key Elements in the History of a Patient with a Breast Complaint

History of current problem (duration, timing, intensity)
Previous breast problems including biopsies
Results of recent mammography
Family history of breast cancer, ovarian cancer
Age at onset of menses and natural or surgical menopause
Age at first full-term pregnancy, number of pregnancies
Use of birth control pills, HRT
Current medications
Past medical and surgical history

HRT, hormone replacement therapy

Abnormalities occurring in young women, those under the age of 30, are likely to be related to benign pathologies such as fibrocystic changes, cysts, and fibroadenomas. Abnormalities in postmenopausal women, such as pain, nipple discharge, and new masses, are much more likely to be related to malignancies. A solid mass in a postmenopausal woman should be considered suspicious for cancer until proven otherwise. Diagnostic problems most often arise in the intermediate group: women aged 30 to 50, who may have either benign or malignant pathology.

Breast cancer risk factors are statistical associations and do not define causality. A greater number of risk factors (Table 18-2) suggest greater risk, but the nature of these interactions is not well understood and awaits further study.

TABLE 18-2 Breast Cancer Risk Factors

Relative Risk	Factor
>4.0	Female

	Age (65+ vs. <65 y, although risk increases across all ages until age 80)
	Certain inherited genetic mutations for breast cancer (BRCA1 and/or BRCA2)
	Two or more first-degree relatives with breast cancer diagnosed at an early age
	Personal history of breast cancer
	High breast tissue density
	Biopsy-confirmed atypical hyperplasia
2.1–4.0	One first-degree relative with breast cancer
	High-dose radiation to chest
	High bone density (postmenopausal)
1.1–2.0	
Factors that affect circulating hormones	Late age at first full-term pregnancy (>30 y)
	Early menarche (<12 y)
	Late menopause (>55 y)
	No full-term pregnancies
	Never breast-fed a child
	Recent oral contraceptive use
	Recent and long-term use of HRT
Other factors	Obesity (postmenopausal)
	Personal history of endometrium, ovary, or colon cancer
	Alcohol consumption
	Height (tall)
	High socioeconomic status
	Jewish heritage

HRT, hormone replacement therapy

Adapted with permission from Hulka BS, Moorman PG. Breast cancer: hormones and other risk factors. Maturitas. 2001;38(1):103–113; discussion 113–106.

Hormone replacement therapy (HRT) has long been known to be associated with an increased risk of breast cancer. Recent data have demonstrated that combination HRT increases breast cancer risk by approximately 75%. The risk of estrogen-only HRT increases the risk of breast cancer, but only when used for >10 years. Studies have also shown that HRT may reduce bone loss and benefit treatment of menopausal symptoms; however, it may increase the risk of heart disease.

Major risk factors for breast cancer include female sex, increasing age, family history, increased breast density, postmenopausal obesity, large amounts of radiation exposure early in life (e.g., radiation treatment to the chest area for childhood cancer), and proliferative pathology with atypia on biopsy (i.e., atypical ductal or lobular hyperplasia). The older women get, the more likely they are to be diagnosed with breast cancer, but at the same time, they become less likely to die from it (Table 18-3). Breast cancer in families featuring an early

age of onset (premenopausal) and in multiple close relatives, bilateral disease, male breast cancer, and breast cancer in combination with ovarian cancer are all more suggestive of a hereditary predisposition (e.g., BRCA).

TABLE 18-3 Age-Specific Probability of Breast Cancer

If Current Age Is:	The Probability of Developing Breast Cancer in the Next 10 y Is (%):	Or 1 in:
20	0.05	1,837
30	0.43	234
40	1.43	70
50	2.51	40
60	3.51	28
70	3.88	26
Lifetime risk	12.28	8

From American Cancer Society. Surveillance Research. Cancer Facts & Figures 2007. Atlanta, GA: American Cancer Society; 2007.

It is estimated that approximately 5% to 10% of breast cancers are related to specific genetic mutations inherited from family members. Certain genes linked to an increased susceptibility of breast cancer have been identified, including most notably, the BRCA genetic mutations. BRCA1 has been mapped to the long arm of chromosome 17 and BRCA2 to the long arm of chromosome 13. The lifetime risk of penetrance (disease expression) in BRCA mutation carriers is 36% to 85% for breast cancer and 16% to 60% for ovarian cancer. In order to best provide options for high-risk screening and prevention, patients suspected to have a hereditary mutation predisposing them for breast cancer should be offered further assessment with a genetic counselor and possible genetic testing (Table 18-4). Both maternal and paternal sides of the family history should be considered. Other familial cancer syndromes, such as Li-Fraumeni and Cowden's, have also been associated with a greater risk of breast cancer.

TABLE 18-4 Guidelines: Referral for Genetic Counseling

The National Comprehensive Cancer Network (NCCN), the American College of Medical Genetics and Genomics, and the National Society of Genetic Counselors provide detailed criteria for identifying candidates for genetic counseling and possible testing for hereditary breast and ovarian cancer (HBOC). NCCN guidelines are updated at least annually on the basis of evidence-based reviews of published studies. Key criteria for hereditary cancer risk evaluation and possible testing are as follows:

Patients with:

- Female breast cancer diagnosed ≤ 50 y
- Triple-negative breast cancer diagnosed ≤ 60 y
- Two or more primary breast cancers
- Invasive ovarian or fallopian tube cancer, or primary peritoneal cancer
- Male breast cancer
- Any HBOC-associated cancers, regardless of age at diagnosis, and of Ashkenazi (central or eastern European) Jewish ancestry
- Patients with breast cancer and first-, second-, or third-degree relatives with: Breast cancer diagnosed ≤ 50 y in one or more relatives
- Invasive ovarian, fallopian tube, or primary peritoneal cancer in one or more relatives
- Breast, prostate, and/or pancreatic cancer, diagnosed at any age in two or more relatives

Management of high-risk patients, with or without confirmation of a genetic mutation, often requires the coordination of a multidisciplinary team. High-risk screening with a clinical breast exam every 6 months, annual mammography, and annual magnetic resonance imaging (MRI) can begin at age 25 or be individualized on the basis of the earliest age of breast cancer onset in the family. Although controversial for normal-risk patients, high-risk patients may also benefit from regular breast self-exam (BSE). Randomized controlled trials have demonstrated the benefit of chemoprevention with agents Tamoxifen and Raloxifene. The use of these drugs in high-risk individuals reduces the incidence of breast cancer by approximately 50%. The potential risks and side effects of these drugs need to be taken into consideration and discussed with the patient prior to initiating chemoprevention. Patients should also have a careful discussion about risk-reducing bilateral mastectomy as well as risk-reducing bilateral salpingo-oophorectomy. Prophylactic mastectomy is associated with approximately 90% risk reduction of breast cancer. The addition of prophylactic oophorectomy in premenopausal women yields approximately 95% risk reduction of breast cancer, whereas prophylactic oophorectomy alone is associated with approximately 50% risk reduction of breast cancer and 90% risk reduction of ovarian cancer. Patients electing to undergo prophylactic bilateral mastectomy should be offered the opportunity to explore breast reconstruction options. Patient education is an essential component of risk management, and it is important that all risks, benefits, and alternate approaches are thoroughly discussed with the patient.

Physical Examination of the Breasts

A systematic approach to the physical examination of the breasts includes both inspection and palpation. Important elements in the breast exam are to be thorough while maintaining patient comfort. The examination begins with the patient in the seated position. Both breasts should be exposed to allow for full inspection and assessment for any breast asymmetry, skin changes (e.g., retraction or erythema), or nipple-areolar abnormalities (e.g., scaling of the nipple or nipple inversion). The breasts are inspected first with the arms at the patient's side and then pressed firmly at her waist in order to contract the pectoralis muscle. This maneuver may accentuate skin retraction associated with a mass. Other maneuvers such as elevating the arms above the head and leaning forward are not routinely necessary; however, they can be utilized as needed (i.e., large pendulous breasts). With the patient still in the seated position, both axillae are examined, with the patient's arm resting over the forearm of the examiner to relax the shoulder musculature, allowing for full assessment of axillary contents. Lymph nodes are best detected as the examiner gently presses superiorly in the axilla and then moves the fingertips inferiorly against the chest wall, trapping lymph nodes between the finger and the chest wall. A careful lymph node examination also involves palpation in the supraclavicular fossae. Palpation of the breasts in the sitting position alone is discouraged because it often yields inaccurate findings for the examiner (as well as for the patient during self-examination). The breasts should be palpated with the patient supine and the arm resting comfortably above the head. This position evenly distributes the breast tissue out over the chest wall, allowing more accurate detection of abnormalities.

There are several different methods of palpating the breast; however, the vertical strip technique is a reliable, evidence-based method shown to have the lowest incidence of missed abnormalities. Palpation of the breast should encompass all breast tissue and cover the perimeter bordered by the clavicle, sternum, axilla, and

inframammary crease. The exam should be performed with a vertical strip pattern covering the entire breast using overlapping dime-sized circular motions of the increasing pressure (light, medium, deep). The pads (not the tips) of the index, middle, and ring fingers are used for palpation. Irregularities are palpated between the skin and the chest wall, not between the two hands of the examiner. The size of any palpable abnormality should be described with the use of a measuring instrument. The examiner should note additional features including mobility, texture, and whether or not there is associated tenderness. The precise location of any abnormality should be described. When annotating location, using the clock-face position and distance from the nipple is helpful (i.e., right breast mass as 12:00, 4 cm from the nipple). It is not necessary to squeeze the nipples during a breast examination, because typically only spontaneous nipple discharge (especially bloody or serous) requires further evaluation. Unilateral nonspontaneous discharge is frequently benign, particularly in younger women. With a history of spontaneous nipple discharge, the source of the discharge should be localized with systematic palpation from the outer breast to the nipple circumferentially around the areola. If discharge is identified, the color should be noted, as well as whether it is bloody, whether more than one duct orifice is involved, and whether it is bilateral. Unilateral bloody single-duct spontaneous discharge is more likely to result from an underlying malignancy, especially if it is associated with a mass in the breast. However, the most common cause of unilateral spontaneous bloody nipple discharge is a benign papilloma.

Diagnostic Evaluation

The foundation of breast cancer screening is the annual mammogram. Large prospective studies evaluating the impact of screening mammogram on breast cancer mortality demonstrate a 40% to 45% reduction in breast cancer deaths in a screened population compared with the years prior to screening. Monthly BSE in addition to mammography does not yield additional improvement in breast cancer survival, yet the fact remains that among patients not engaged in screening, such as those under age 40, the majority of breast cancers are diagnosed after a patient reports a self-detected lump. Therefore, women should be encouraged to seek medical attention if a new breast mass or other abnormality is found. (The current recommendations for breast cancer screening from the American Cancer Society are shown in Table 18-5.)

TABLE 18-5 American Cancer Society Guidelines for Breast Cancer Screening

Ages 40–44	Women should have the choice to start annual breast cancer screening with mammograms if they wish to do so.
Ages 45–54	Women should get mammograms every year.
Ages 55+	Women can switch to mammograms every 2 y, or continue yearly screening. Screening should continue as long as a woman is in good health and is expected to live 10 more y or longer.

From American Cancer Society. American Cancer Society recommendations for the early detection of breast cancer. Also available at <https://www.cancer.org/cancer/breast-cancer/screening-tests-and-early-detection/american-cancer-society-recommendations-for-the-early-detection-of-breast-cancer.html>. Accessed October, 2015.

Mammography

Screening mammography is an x-ray image with two views of each breast: Craniocaudal (CC) and median lateral oblique (MLO), with identifiable markers placed on the nipple and any visible or palpable lesions. Film labels are by convention located on the lateral aspect of a CC view and the superior aspect of an MLO view,

allowing the reader to determine the quadrant wherein an abnormality is located (Figure 18-3). The x-ray modality can demonstrate differences in the density of breast tissue, architectural distortion of the tissue planes, asymmetry such as unilateral nipple retraction, and calcifications ranging from those associated with benign involutional changes to suspicious microcalcifications that can be described as pleomorphic, clustered, linear, or branching. The findings are scored for level of suspicion according to the Breast Imaging Reporting and Data System classification (Table 18-6), which corresponds to the need for additional studies or interval follow-up. The assigned score is inherently subjective to the radiologist and includes a comparison with mammograms from previous years.

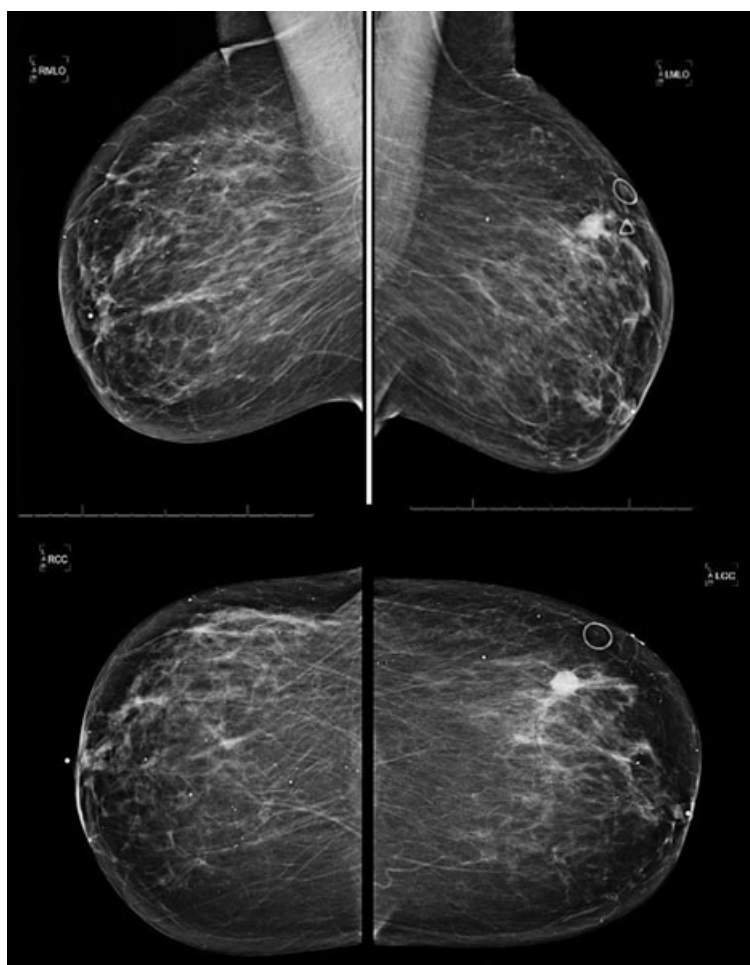

Figure 18-3 Median lateral oblique and craniocaudal views of right and left breasts showing a left spiculated lesion.

TABLE 18-6 Breast Imaging Reporting and Data System Classification for Mammogram Findings	
Category 0	Needs additional imaging evaluation
Category 1	Negative
Category 2	Benign finding
Category 3	Probably benign finding—short interval follow-up suggested
Category 4	Suspicious abnormality—biopsy should be considered

Additional diagnostic views involve tissue compression and magnification, which can resolve summation artifact, eliminate a perceived density, or enhance the spiculated contours of an actual mass lesion or a cluster of microcalcifications.

Although mammography is an effective tool for screening, it is not a definitive diagnostic study. The false negative rate of mammography is 10% to 20%. Any physical finding or mammographic abnormality must be further evaluated on clinical grounds as well as with additional diagnostic studies, usually combined with a biopsy.

Technological advances in mammography include computer-assisted detection software, which highlights potentially suspicious patterns on a digital image, as well as digital mammography, which is a technique that eliminates photographic film and creates digital images that can be processed to enhance contrast in dense soft tissue. Both of these techniques increase sensitivity and the breast cancer detection rate. The overall diagnostic accuracy of digital and film mammography as a means of screening for breast cancer is similar, but digital mammography is more accurate in women under the age of 50, women with radiographically dense breasts, and premenopausal or perimenopausal women.

Ultrasound

Ultrasonography of the breast is a diagnostic adjunct to mammography. It is particularly valuable in characterizing a mammographic density or palpable mass as cystic or solid, and in guiding core-needle biopsy. Benign sonographic features of masses include well-demarcated borders, posterior enhancement, and absence of internal echoes (characteristic of cysts). Features suspicious for malignancy include poorly demarcated borders, posterior shadowing, heterogeneous internal echoes, and a “taller than wide” orientation that invades across tissue planes.

Magnetic Resonance Imaging

MRI uses the physical characteristics of fat, water, and intravenous gadolinium contrast in magnetic fields to produce breast images with improved resolution of soft tissues. Dense breast tissue, scars, and implants, which may make mammography less sensitive, do not interfere with MRI diagnosis. In addition to such “problem-solving” applications, MRI has been shown to be a more sensitive screening test than mammography, and is appropriate in women who carry a deleterious BRCA1 or BRCA2 mutation or who by family history and other risk factors, carry at least a 20% lifetime risk of breast cancer. The development of biopsy equipment compatible with magnetic fields allows MRI-directed breast biopsy when a suspicious lesion is detected by MRI alone.

Tissue Sampling Techniques

The definitive diagnosis of breast lesions depends on microscopic examination of tissue by either cytology (individual cells obtained by fine-needle aspiration) or histology (samples of tissue obtained by core-needle or surgical biopsy). Cytology specimens can be air-dried and stained in minutes, providing rapid diagnosis of a suspected malignancy; however, this method is not as accurate as core-needle biopsy. Histologic specimens obtained from a core-needle biopsy (preferred) or surgical excision provide pieces of tissue that can be

processed for special staining techniques to demonstrate invasive versus *in situ* carcinoma, the type of cancer, and the expression of estrogen, progesterone, and human epidermal growth factor 2 receptor (HER-2/*neu*).

The majority of lesions are detected radiologically and must be biopsied under radiologic guidance. Mass lesions are efficiently biopsied by ultrasound guidance, but microcalcifications and subtle abnormalities require stereotactic localization in the mammography suite (Figure 18-4).

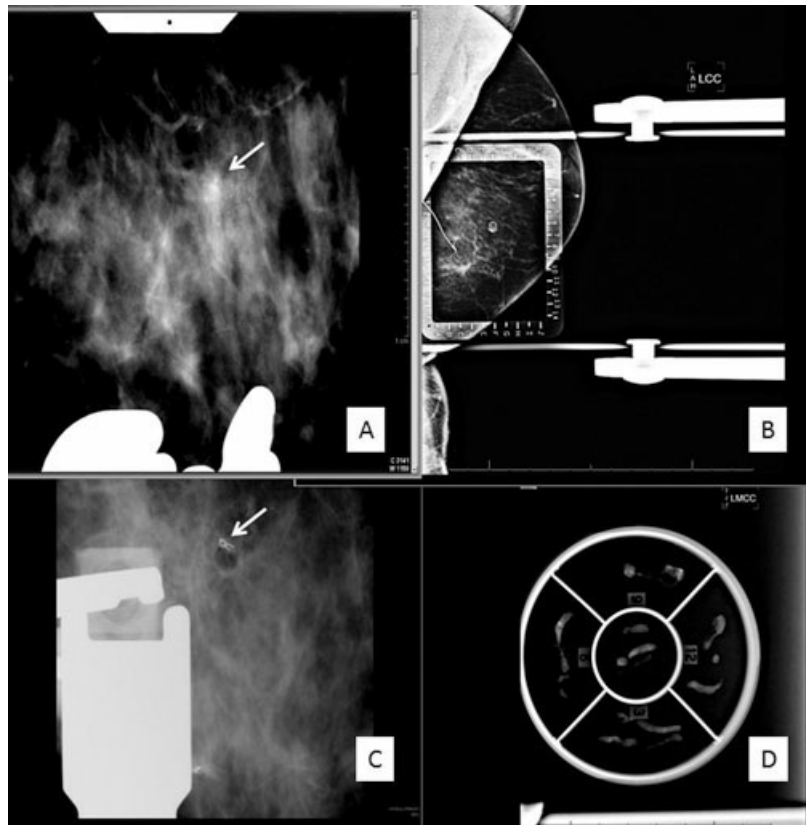

Figure 18-4 Stereotactic biopsy of mammographically detected lesion. **A**, Suspicious microcalcifications (*arrow*). **B**, With the patient positioned on a stereotactic biopsy table, the lesion is localized for a core-needle biopsy. **C**, A clip (*arrow*) is deployed at the site of biopsy for future reference. **D**, The specimen cores are radiographed to demonstrate targeted microcalcifications.

Any needle biopsy must be regarded as only a sampling, and verification that a lesion is benign requires the so-called triple test: concordance between clinical exam, radiographic appearance, and pathology. If the needle biopsy results are discordant, an excisional biopsy is necessary. Open excisional biopsy without a prior needle biopsy can lead to less than optimal management of a malignancy because of possible positive margins, cosmetically unfavorable incision placement, and the need to go back to the operating room for lymph node staging in the case of invasive disease.

Evaluation of the Patient with a Breast Mass

The evaluation of a patient presenting with a complaint of breast mass depends on patient age and physical findings. If physical and radiographic examinations show typical areas of fibroglandular tissue without a discrete mass, the patient should be reevaluated in 6 to 12 weeks. If there is a question as to whether the

physical findings reveal a specific area of thickening or discrete mass, a workup should be initiated along the lines of the presented algorithm (Figure 18-5). All patients felt to have a discrete, persistent mass require tissue diagnosis.

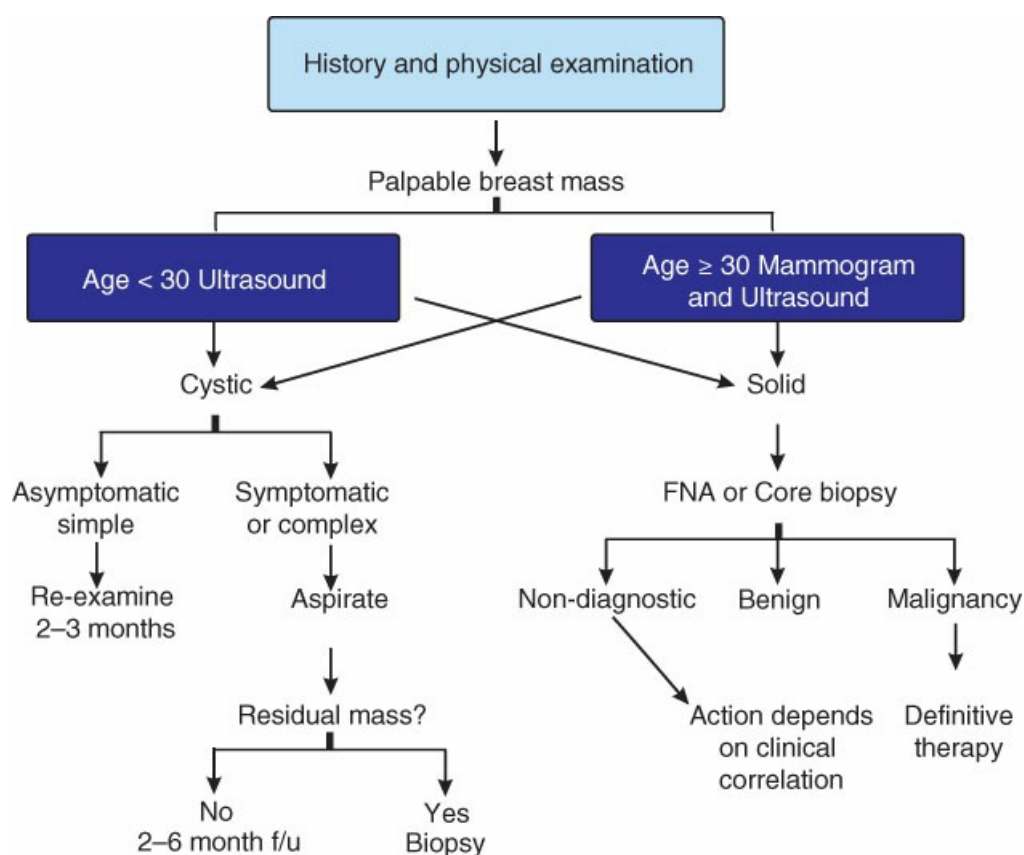

Figure 18-5 Algorithm for evaluation of a palpable mass. f/u, follow-up; FNA, fine-needle aspiration.

BENIGN CONDITIONS OF THE BREAST

Breast Pain

Mild, cyclic bilateral breast tenderness and swelling is a common experience a few days preceding the menses and rarely prompts medical consultation. Although it is distinctly unusual for the presence of breast cancer to be signaled by pain, persistent or unilateral pain and tenderness can be a cause of alarm. A thorough clinical evaluation and appropriate diagnostic workup should be performed. Musculoskeletal causes and angina should be considered, and breast imaging such as mammogram and ultrasound should be used to rule out a malignancy. In the absence of any physical or radiologic abnormality, reassurance and a follow-up examination in a few months often provide adequate relief.

Hormonal stimulation of glandular breast tissue is thought to be the underlying cause of mastalgia. Discontinuing HRT in postmenopausal women with breast pain is recommended. Other therapeutic measures include the use of a compressive elastic style of bra (sport or minimizer bra), reducing caffeine consumption, nonsteroidal anti-inflammatory analgesics, and evening primrose oil capsules. Danazol, an androgen analogue, and Tamoxifen have shown to be effective in relieving breast pain and tenderness, but should be used only after failure of the previous measures because of adverse effects, including deepening of

the voice and hirsutism (Danazol), and night sweat, hot flashes, and thromboembolic and endometrial risk (Tamoxifen).

Fibroadenoma

Fibroadenoma is a very common benign tumor of the breast. It usually occurs in young women (late teens to early 30s), although it may develop at any age. Typically, the fibroadenoma is 1 to 3 cm in size and is palpated as a freely movable, discrete, firm, rounded mass in the breast. Histologically, fibroadenomas are composed of fibrous stromal tissue and tissue clefts lined with normal epithelium. Fine-needle aspiration or core biopsy can establish the diagnosis. Fibroadenomas resemble normal mammary lobules in that they show lactation in pregnancy and involution in menopause, an example of the aberrancies of normal development and involution concept that supports observation rather than excision.

For young women with a typical clinical presentation and cytologic diagnosis of fibroadenoma, excision is not required if the fibroadenoma is small (<3 cm). In this group, approximately 50% of fibroadenomas involute within 5 years. Stable fibroadenomas may be followed. Hormonal stimulation during pregnancy may cause rapid growth of a fibroadenoma and require its excision. Giant fibroadenoma is an uncommon benign tumor in adolescent girls. Core-needle biopsy should be performed prior to excision to distinguish the relatively rare phyllodes tumor, a usually benign (90%) tumor of the stromal elements requiring wide margins of resection to prevent local recurrence.

Breast Cyst

A cyst is the most common cause of breast mass in women in their fourth and fifth decades of life. Cysts may be solitary or multiple, and present as firm, mobile, slightly tender masses, often with less well-defined borders compared with fibroadenomas. Unlike fibroadenomas, the size and degree of tenderness of a cyst typically fluctuates with the menstrual cycle. Screening mammography will frequently detect nonpalpable cysts. Ultrasonography is very useful in demonstrating a simple cyst as a well-demarcated, hypoechoic mass with a posterior enhancement of transmission (Figure 18-6).

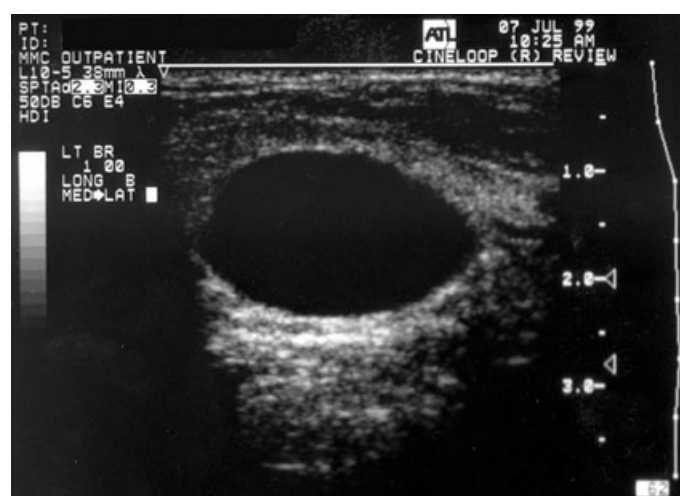

Figure 18-6 Sonogram of a simple breast cyst.

Such an appearance is diagnostic and does not require biopsy. Aspiration may be performed on large, symptomatic cysts. The resulting fluid may be straw-colored or greenish, and cytologic analysis is unnecessary.

The ultrasound appearance of complex cysts shows internal echoes or an associated solid component. Mammography and core-needle biopsy are warranted prior to excision, so that if a malignancy is diagnosed, an appropriate resection may be planned.

Nipple Discharge

The most common cause of nipple discharge is duct ectasia, a nonneoplastic condition characterized by multiple dilated ducts in the subareolar space. The nipple discharge may be clear, milky, or green-brown. The discharge should be applied to occult blood test paper and further evaluation performed when blood is present. Persistent, spontaneous discharge from a single-duct and bloody discharge are considered pathologic. The incidence of malignancy is 10% to 15% in unilateral, bloody nipple discharge. An intraductal papilloma is the usual cause in the remaining instances. An intraductal papilloma is a local proliferation of ductal epithelial cells that typically presents in women in their fourth or fifth decade of life.

Systematic palpation around the nipple-areolar complex can frequently identify the discharging duct. A ductogram is a technically difficult study that rarely alters the surgical management, and thus can be avoided. Mammography is important to evaluate for malignancy, and breast ultrasound with or without biopsy may prove diagnostic. In the absence of clinical or radiologic evidence of malignancy, duct excision through a circumareolar incision allows definitive histologic diagnosis and eliminates the discharge with a cosmetically acceptable result.

The Erythematous Breast

When a woman presents with a breast that is warm, edematous, and erythematous, the differential diagnosis revolves around an infectious process such as mastitis or breast abscess versus malignancy presenting as inflammatory breast cancer. A careful history must be taken to assess risk factors and onset and the time course of symptoms. Mastitis is most commonly associated with lactation. In nonlactating women, especially smokers, recurrent retroareolar abscesses may occur with chronic inflammation and fistula formation between the skin and the duct. In a postmenopausal woman, the likelihood of breast cancer is higher. The patient may admit to a known breast lump that was asymptomatic and is only now brought to attention because of the redness, but inflammatory breast cancer can occur with diffuse breast swelling and no discrete mass.

Physical findings include erythema spreading in a lymphangitic pattern from areola toward the axilla, skin thickening with accentuation of the pores (*peau d'orange*), lymphadenopathy, overall breast enlargement and heaviness, and a mass that may be fluctuant. Pain is not usual in malignancy, whereas abscesses are exquisitely tender. The nipple can be deformed in either cancer or recurrent retroareolar abscess. Diagnostic imaging includes mammography and ultrasound. In cases where no mass is demonstrated by these modalities, breast MRI is useful. Fine-needle aspiration of a mass can establish the presence of malignancy in minutes, but core-needle biopsies should also be obtained for immunohistochemical studies to plan primary systemic therapy. Punch biopsy of skin may show dilated lymphatic channels carrying malignant cells, but it is not necessary to demonstrate these in order to make a clinical diagnosis of inflammatory breast cancer.

Ultrasound demonstrates drainable fluid collections. Repeated aspiration of a breast abscess combined

with antibiotics may allow resolution of the abscess without open drainage. Chronic retroareolar inflammation and mammary duct fistula require antibiotics with coverage of anaerobic organisms followed by excision of the subareolar ducts including the fistula tract. Mastitis in lactating women is usually caused by staphylococci or streptococci. Appropriate antibiotics such as dicloxacillin or clindamycin should bring prompt relief. Breastfeeding may continue on the unaffected breast, whereas the use of a breast pump is helpful in reducing congestion of the infected breast.

BREAST CANCER

Women in the United States have a one in eight approximate lifetime risk of breast cancer. It is the most frequently diagnosed female cancer and the second leading cause of cancer death in women. Although incidence rates have been increasing, the rate of increase has slowed in the past decade. Approximately 25% of new cancers are *in situ*. The rise in the detection of ductal carcinoma *in situ* is a result of the increased use of screening mammography, which detects breast cancers before they are palpable.

The earliest sign of a breast cancer is usually an abnormality on a mammogram. As breast cancers grow, they can produce a palpable mass that is often hard and irregular. Other signs may include thickening, swelling, skin irritation, or dimpling. Nipple changes caused by breast cancer can include scaliness and dryness, ulceration, retraction, or discharge.

In most cases of breast cancer, the cause is unknown, but many risk factors such as hormonal, environmental, and lifestyle factors have been identified. About 10% of cancers are related to genetic factors. Approximately 1% of breast cancers occur in men.

Histologic Types of Breast Cancer

Ductal cancer *in situ* (DCIS), also known as intraductal carcinoma, is a preinvasive form of ductal cancer. If not treated adequately, invasive cancer may develop in 30% to 50% of patients over 10 years (Figure 18-7). The typical appearance of DCIS on mammography is microcalcifications; there is rarely a mass on physical examination or mammography. The histologic types of DCIS include solid, cribriform, micropapillary, and comedo type. DCIS can be classified on the basis of nuclear grades 1, 2, and 3, with grade 1 being the most favorable. Patients with comedo-type necrosis and/or high-grade lesions have an increased risk of recurrence and of the lesion developing into invasive cancer.

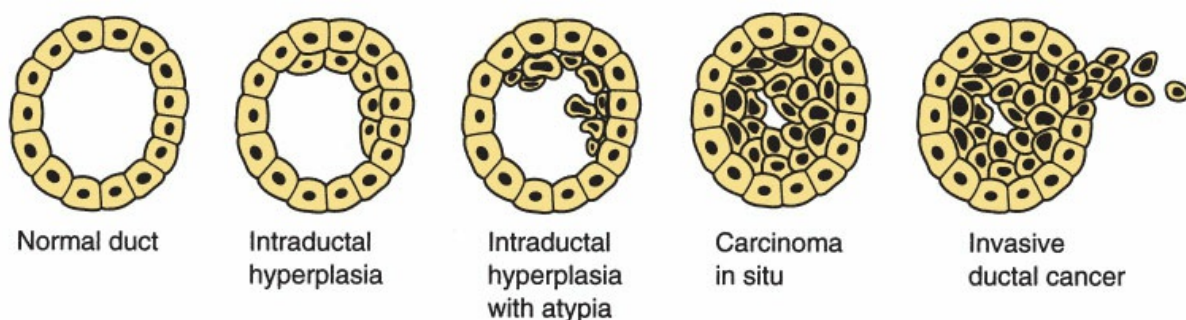

Figure 18-7 The evolution from normal duct to invasive cancer. (Adapted with permission from Love SM. Dr. Susan Love's Breast Book Reading, MA: Addison-Wesley Longman; 1990:192. Copyright © 1990, 1991 by

Susan M. Love, MD. Reprinted by permission of Addison-Wesley Longman, Inc).

Infiltrating ductal carcinoma constitutes approximately 80% of invasive breast cancers. It produces the characteristic firm, irregular mass on physical examination. These masses are characteristically better defined mammographically and histologically compared with infiltrating lobular cancers.

Infiltrating lobular carcinoma makes up approximately 10% of breast cancers and is often difficult to detect mammographically and on physical examination because of its indistinct borders. It is characterized by a higher incidence of multicentricity and bilateral presentation.

Tubular carcinoma, a very well-differentiated form of ductal carcinoma, constitutes approximately 1% to 2% of breast cancers. It is so named because it forms small tubules, randomly arranged, each lined by a single uniform row of cells. This subtype tends to occur in women who are slightly younger than the average patient with breast cancer. The prognosis is better than with other infiltrating ductal carcinomas.

Medullary carcinoma, another variant of infiltrating ductal cancer, is characterized by extensive tumor invasion by small lymphocytes and is slightly less well differentiated than tubular carcinoma. It constitutes approximately 5% of breast carcinomas. At diagnosis, it tends to be rapidly growing and large, and it is often associated with DCIS. It less commonly metastasizes to regional lymph nodes and has a better prognosis than the typical infiltrating ductal carcinoma.

Colloid or mucinous carcinoma is also a variant of infiltrating ductal cancer and accounts for approximately 2% to 3% of breast carcinomas. It is characterized histologically by clumps and strands of epithelial cells in pools of mucoid material. It grows slowly and occurs more often in older women. The pure type has a relatively good prognosis.

True papillary carcinoma accounts for approximately 1% of breast carcinomas. These tumors can be difficult to distinguish histologically from intraductal papilloma, a benign lesion. They tend to be quite small, and even when they metastasize to regional nodes, they have a better prognosis than ductal carcinomas because of their slower rate of growth.

Inflammatory carcinoma accounts for 3% of all breast cancers and presents with skin edema (peau d'orange) and erythema. The skin edema is secondary to dermal lymphatics congested with malignant cells that are generally ductal in origin. Inflammatory carcinoma of the breast has a poor prognosis, with approximately 25% of patients alive 5 years later.

Paget's disease of the nipple is a cutaneous nipple abnormality, which may be moist and exudative, dry and scaly, erosive, or just a thickened area. The patient may note itching, burning, or sticking pain in the nipple. As time passes, the lesion spreads out from the duct orifice. Histologically, the dermis is infiltrated by Paget's cells, which are of ductal origin, large and pale, with large nuclei, prominent nucleoli, and abundant cytoplasm. Paget's disease of the nipple is seen in approximately 3% of breast cancers and is usually, but not always, associated with an underlying malignancy, which is palpable in half of cases. It may originate in DCIS or in an invasive cancer.

Paget's disease of the nipple is often misdiagnosed as a simple dermatologic eruption and treated with ointments and creams for prolonged periods, during which time the cancer progresses. If a lesion is clinically suspicious for Paget's disease, a nipple biopsy should be done.

Maligancies that rarely occur in the breast include sarcomas, lymphomas, and leukemia.

Staging

The treatment for breast cancer depends on the likelihood of local recurrence and distant spread. The most common areas of distant metastasis of breast cancer are bone, lung, liver, and brain. The risk for distant spread is related to tumor size and lymph node involvement, as well as with molecular features (e.g., HER2 positive, triple negative) and tumor genomic biomarker assays. These elements define the patient's stage of disease (TNM staging for breast cancer can be found at <https://cancerstaging.org/references-tools/deskreferences/Pages/Breast-Cancer-Staging.aspx>).

Besides TNM status, other factors are taken into account when planning therapy for breast cancer. These include the estrogen receptor status, the histopathologic grade of the tumor, and the mitotic index. HER-2/*neu*, an oncogene produced by some tumors, predicts a poorer prognosis as well as the likelihood of a response to Herceptin, a monoclonal antibody.

When the patient's risk for metastatic disease is low (tumor size <5 cm, no palpable lymphadenopathy and no symptoms), extensive staging evaluation is not required. Patients with more advanced disease or concerning systemic symptoms should have comprehensive staging (e.g., computed tomography, bone scan, positron emission tomography) before surgical treatment.

Prognosis

The most important prognostic factors for breast cancer are related to the stage of disease (Table 18-7). Important factors determining disease-free and overall survival include axillary node status, tumor size, hormone-receptor (ER) status, HER2 receptor status, and tumor genomic assays. The risk of developing a second primary breast cancer is approximately 1% per year for the first 15 years. The risk of recurrence, while never reaching 0%, reduces over time.

TABLE 18-7 Five-Year Relative Survival Rates for Patients with Treated Breast Cancer by Stage

Stage	Survival Rate (%)
I	96
II	82
III	53
IV	18

Rates adjusted for deaths from other causes.

Follow-up

Follow-up for breast cancer patients should include bilateral mammogram 6 months after completion of radiation therapy following lumpectomy and yearly thereafter. After mastectomy, contralateral breast mammogram should be performed annually. Physical examination should be done every 3 to 6 months for 3 years and then annually. Other studies to detect metastasis are not cost-effective and should be performed only when indicated by symptoms or physical findings.

Treatment of Breast Cancer

Breast cancer treatment is a multidisciplinary effort involving radiologists, breast and plastic surgeons, medical and radiation oncologists, pathologists, gynecologists, oncology nurses, social workers, and psychiatrists. It includes local, adjuvant, and neoadjuvant treatment designed to cure, to reduce systemic recurrence, and to increase survival and quality of life.

Cancer is a disorder of individual cells, and treatment, whether local or systemic, is directed at eliminating these abnormal cells. Early-stage breast cancer, stage 0, I, or II, is regarded as potentially curable, meaning that once the cancer is treated, it may never recur. Later-stage breast cancer, stage III or IV, is treatable. In either case, however, surveillance continues for the rest of the patient's life.

The treatment of breast cancer is both local and systemic. Local treatments include surgery and radiation. Systemic treatments are intravenous and oral medicines.

Local Treatments

Surgery

The choice of surgical option should balance the extent of disease with the morbidity of treatment. Noninvasive disease (DCIS) does not require axillary staging unless it is extensive. Lumpectomy is usually feasible in tumors under 4 cm, depending on the size of the breast. Lumpectomy is often accompanied by postoperative radiation.

There is no statistically significant difference in 5-year survival between lumpectomy with radiation and mastectomy. The two options are essentially equivalent with regard to local recurrence. The type of breast cancer, such as ductal versus lobular cancer, is not a major factor in the choice of surgical treatment. Prophylactic (bilateral total) mastectomy is an option for patients whose risk is very high.

Lumpectomy, wide excision, segmental, and partial mastectomy all refer to the excision of malignancy with a circumferential margin of microscopically normal tissue. Lumpectomy may be used in the treatment of DCIS and invasive carcinoma.

Total, or simple, mastectomy removes the entire breast with the pectoralis major fascia. Modified radical mastectomy is total mastectomy with axillary dissection. Dermal lymphatic involvement, diffuse or multiple tumors, unwillingness or inability to undergo radiation therapy, and the expectation of a cosmetically unacceptable result are relative indications for mastectomy.

Breast reconstruction, using prosthetic implants or autologous tissue, should be discussed with all mastectomy patients; it can be performed under the same anesthesia as mastectomy or delayed. The breast may be reconstructed using a saline or silicone prosthesis or the patient's own tissue from the abdomen, latissimus, or gluteal tissues. The federal Women's Health and Cancer Rights Act requires health insurers that cover mastectomies to cover some form of breast reconstruction as well.

Assessment of the axilla is essential in staging and treating breast cancer. Since the first report of a pilot study in 1993, sentinel node biopsy has become the standard of care for early breast cancer. In a clinically negative axilla, injection of a radioactive colloid and/or blue dye into the breast enables the surgeon to identify the first lymph node that receives drainage from the breast. Typically, only a few nodes will pick up the marker. These nodes may be identified and removed with a much smaller incision, less dissection, and less risk

of disrupting the axillary nerves and lymphatic drainage of the arm. Staging of the regional nodes is then based upon histopathologic analysis of the sentinel node(s). Axillary dissection, which may be indicated in the presence of a positive sentinel node or a clinically positive axilla, removes the level I (in the axillary fat pad, lateral to the pectoralis major muscle), level II (beneath the pectoralis major muscle), and sometimes level III (superomedial to the pectoralis minor muscle) lymph nodes. Recent clinical trial data indicate that under very specific conditions, two positive sentinel nodes with limited sentinel node involvement in one to two nodes may receive radiation instead of axillary dissection. The use of neoadjuvant chemotherapy has been demonstrated in certain cases to convert clinically node-positive patients to node negative, enabling sentinel node biopsy instead of axillary dissection.

Radiation Treatment

Following lumpectomy, radiation reduces the recurrence rate from about 30% to about 10%. Pregnancy and previous radiation to the same field are absolute contraindications to radiation therapy. Relative contraindications include previous radiation to the same general area, underlying pulmonary disease or cardiomyopathy, significant vasculitis, and inability to be positioned for radiation treatment. Omitting radiation may be considered if the patient is at least 65 years old, has a single cancer <2 cm completely excised, and has negative lymph nodes, especially if the tumor is hormone-receptor positive. Studies have also successfully investigated the omission of radiation in low-risk DCIS (e.g., low-grade, ER-positive, wide margins).

Whole-breast external beam radiation treatments each take only a few minutes and are given 5 days a week for a period of at least 4 to 6 weeks, usually with a “boost” to the tumor bed. Tangential fields (giving the treatments from multiple angles across the chest) spare underlying organs such as the heart and lungs.

Partial breast irradiation, in which the local area of the lumpectomy is radiated more intensively with external beams, radioactive material in a balloon, or radioactive seeds, is briefer and may have superior cosmetic results. Studies are ongoing, and whole-breast radiation is still the standard of care.

Systemic Treatments

The development of an increasingly effective array of adjuvant systemic treatments is thought to be largely responsible for the recent gradual improvement in breast cancer survival. This remains an area of rapid innovation and frequent change.

Hormonal Therapy

Hormonal therapy is generally used after surgery, chemotherapy, and radiation have been completed, although in some situations, it may be used as a sole therapy. Selective estrogen receptor modulators, particularly Tamoxifen, act as estrogen receptor antagonists in breast tissue and as estrogen agonists in bone. They are used to treat estrogen receptor-positive (ER+) tumors, reducing the incidence of contralateral breast cancer by approximately 40% and also recurrence. Tamoxifen is also used for prophylaxis in high-risk women. Aromatase inhibitors (AIs), such as letrozole, anastrozole, and exemestane, are being used with increasing frequency as an alternative or supplement to Tamoxifen. As a class of drugs, they have been shown to decrease circulating estrogen levels by approximately 90% in postmenopausal women, and they may be superior to Tamoxifen in prolonging disease-free survival. Multiple regimens are currently in use and in trial. The use of

Tamoxifen or AI therapy is typically of 5 to 10 years duration.

Chemotherapy

Indications to consider chemotherapy include node-positive disease or tumors >1 cm in greatest diameter. Increasingly, multiple-gene assays that predict recurrence and response to treatment can be used to decide which patients with early-stage, ER+, node-negative cancers are likely to benefit from chemotherapy and which are not. The most commonly used regimen includes an anthracycline, a taxane, and possibly an alkylating agent. Many new regimens are currently under study. Chemotherapy may be given as the first treatment (called “neoadjuvant” when given prior to surgery) to reduce or downstage tumors and axillary involvement facilitating surgery, especially if breast conservation is pursued.

Cytotoxic chemotherapy refers to chemical agents that kill cells. It is rarely ever given as a single agent in the treatment of breast cancer. The best-studied regimen includes cyclophosphamide, methotrexate, and 5-fluorouracil, which was the standard for many years. It has been superseded by the development of taxanes and the inclusion of anthracyclines (which produce a small but significant improvement in survival). The inclusion of a taxane (such as paclitaxel and docetaxel) produces a 20% improvement in 5-year survival.

Biologic therapies for breast cancer are based on physiologic mechanisms, supporting activities of the immune system in targeting specific antigens. For example, HER2-targeted therapies such as Trastuzumab specifically block the HER2 receptor to inhibit the growth of cancer cells. Trastuzumab improves survival in patients with HER-2–positive tumors. Other agents in this class are presently being developed.

Treatment of Male Breast Cancer

Mastectomy is the standard surgical treatment of operable breast cancer in men, because the breast is usually small. Most of these cancers are hormone-receptor positive. Evidence-based treatment regimens are difficult to develop because of the rarity of the disease. In general, all modalities of treatment are similar to those for women, including the use of radiation, antiestrogen therapy, chemotherapy, and Trastuzumab.

Treatment of Recurrence and Metastasis

Local tumor recurrence in the breast after lumpectomy is typically treated with mastectomy. If radiation was never given, a small recurrence may be treated with lumpectomy and radiation. Local recurrence after mastectomy is treated with surgical excision, if possible, and radiation to the area, if not contraindicated. Early recurrences are treated with systemic chemotherapy. Local recurrence has a good prognosis in the absence of concomitant systemic recurrence.

Metastatic disease is treated with primary systemic therapy, which can consist of antiestrogen therapy, chemotherapy, and biologic treatments. Brain metastases, which are often multiple, are treated with radiation. Bony metastases are treated with radiation and surgical fixation if there is associated pain or a high risk of fracture. Radioactive strontium (^{89}Sr) is used for widespread and painful bony metastases. Bisphosphonates support bone strength, lessen the risk of fracture, and may reduce bone pain.

Complications of Treatment

Surgery

Most patients undergo treatment of breast disease without complication. It is important, however, to be aware

of the potential problems that may arise as a consequence of surgical and nonsurgical therapy in the management of breast disease.

Adverse effects of breast surgery include bleeding, infection, development of seroma, inflammation, pain and tenderness, swelling, and deformity. Some cosmetic problems can be corrected at least in part by plastic surgery. In addition, mastectomy can be complicated by flap necrosis.

Axillary lymph node dissection causes some degree of lymphedema, usually not severe, in up to 25% of patients. Decreased range of motion in the shoulder is almost always overcome by postoperative exercises. Damage to an intercostobrachial nerve may result in loss of sensation to the skin of the inner upper arm; other nerve injury is uncommon. The incidence of these complications is less with sentinel node biopsy, because of the less extensive dissection.

New axillary lymphatic reconstructive procedures have been introduced with the potential to reduce the risk of lymphedema when an axillary dissection is performed. Long-term results are pending.

Reconstruction with implants has a somewhat higher risk of infection and in the long term may develop contracture of the capsule. All methods may result in chronic pain. Silicone breast implants have never been shown to cause significant systemic illness, although rupture and leakage can cause local problems and require further surgery. All implants may eventually fail with time. Musculocutaneous flaps from the abdomen, latissimus, or gluteal region may cause weakness or deformity in the donor area. These flaps are also at risk for ischemic necrosis (free flaps are particularly vulnerable).

Radiation Treatment

A common side effect early after radiation treatment is breast edema with altered sensation. Fat necrosis may also occur. Bilateral discrepancy in the size and shape of the breasts is exacerbated by radiation. Chronic changes may progress to fibrosis and hyperpigmentation. Pneumonitis and bone necrosis are rare. There is a low risk of secondary cancers.

Whole-breast radiation treatments gradually produce short-term symptoms similar to those of severe sunburn, including weakness and fatigue, skin irritation and redness, pain and tenderness. Long-term adverse effects may include fat necrosis, fibrosis, poor wound healing, deformity, and hyperpigmentation. Pericardial and pulmonary fibroses are rare.

Partial breast irradiation is given over a shorter period of time and a smaller area than whole-breast radiation, but the effects are otherwise much the same.

Systemic Treatments

The adverse effects listed here are only the most common or dramatic.

Common side effects of Tamoxifen are fatigue, night sweats, hot flashes, fluid retention, vaginitis, and thrombocytopenia. Serious side effects are much less common and include deep vein thrombosis, pulmonary embolism, stroke, hepatotoxicity, and endometrial cancer. AIs cause fewer blood clots than Tamoxifen and do not cause endometrial cancer. Adverse reactions include osteoporosis, fractures, muscle and joint pains, and hot flashes.

Chemotherapies in general act on cell reproduction. Normal, necessary cells are affected, and those in bone marrow and the lining of the gut are particularly vulnerable. Common adverse effects of chemotherapy include nausea, vomiting, bone marrow suppression, stomatitis, and alopecia. Resulting problems include

infection and bleeding. Recombinant erythropoietin and granulocyte colony-stimulating factor have made it possible to keep hematocrit and neutrophil counts at acceptable levels. Anthracyclines cause dose-dependent cardiotoxicity.

Serious adverse effects of taxanes include anaphylactic reactions, bone marrow suppression, and marked fluid retention. Common adverse effects include gastrointestinal bleeding, nausea, vomiting, diarrhea, fever, chills, rashes, peripheral neuropathies, dyspnea, and tachycardia.

In patients with no preexisting conditions, adverse effects of Trastuzumab are usually mild but may include significant cardiac or pulmonary toxicity as well as fever, nausea, vomiting, diarrhea, weakness, headache, anemia, neutropenia, tumor pain, cough, dyspnea, and infusion reactions. Combining Trastuzumab with chemotherapy (e.g., Adriamycin) increases cardiac risk.

The common adverse effect of nausea can be treated effectively.

Summary of Treatment

The treatment of breast cancer is a daunting task. It takes a long time and often has many complications and setbacks. It is frightening for the patient; in addition to the fear of death, which lessens over time for most patients, it involves many complex choices with unpredictable outcomes. In addition, it is never over. Unlike early colon cancer, which, if it does not recur within 5 years, can be regarded as cured, and unlike pancreatic cancer, which usually shows rapid progression, most breast cancer has a relatively indolent course and can recur after decades. As mentioned in the beginning, treatment is a team effort, and the most important member of the team is the patient, who must undergo pain, disfigurement, and constant conscientious effort through surgeries, chemotherapy and radiation treatments, follow-up tests, and many visits to doctors.

SUGGESTED READINGS

- Amin AL, Purdy AC, Mattingly JD, et al. Benign breast disease. *Surg Clin North Am*. 2013;93(2):299–308. doi:10.1016/j.suc.2013.01.001.
- Gradishar WJ, Anderson BO, Balassanian R, et al. NCCN guidelines insights: breast cancer, version 1.2017. *J Natl Compr Canc Netw*. 2017;15(4):433–451.
- Orr B, Kelley JL 3rd. Benign breast diseases: evaluation and management. *Clin Obstet Gynecol*. 2016;59(4):710–726.

Sample Questions

Questions

Choose the best answer for the question.

1. A 35-year-old woman comes to clinic because of right breast pain for the past 3 months. The pain is cyclical in nature. Her mother and two maternal aunts were all diagnosed with breast cancer in their 30s. There are no abnormal findings on exam, and a recent diagnostic mammogram and ultrasound are normal. Which of the following would be the most appropriate option for management?

- A. Prophylactic right breast mastectomy
 - B. Chemoprevention with an oral contraceptive
 - C. High-risk screening and genetic counseling
 - D. Reassurance and routine observation
 - E. Prophylactic hysterectomy
2. A 35-year-old woman comes to clinic because of a 2-month history of thickening in the upper outer quadrant of her left breast. The patient's mother had breast cancer at age 48. Physical examination shows a slight retraction of the skin in the upper outer quadrant when the patient is upright. The breast tissue in that quadrant is rather firm, with the impression of a poorly demarcated thickening. A mammogram also shows dense tissue with no distinct mass or suspicious microcalcifications. What is the next step in the evaluation?
- A. Reexamination in 3 months
 - B. Ultrasound of the palpable area
 - C. Excisional biopsy
 - D. Stereotactic biopsy
 - E. Giving a 2-week course of the antibiotic, clindamycin
3. A 51-year-old woman comes to clinic because of a mass in the left breast for 2 weeks. She has no previous history of breast problems. Her last menstrual period was 1 week ago, menarche was at age 12, and she had her first child at age 30. She has no history of any major medical illness. Her paternal aunt had breast cancer at age 75. On physical examination, she has a 1-cm mass in the upper outer quadrant of the left breast. The mass is firm and freely movable with indistinct borders. There is minimal tenderness and skin dimpling over the mass. There is no nipple discharge and no axillary lymphadenopathy. The mammogram and breast ultrasound are normal. A biopsy shows cancer. Which of the following is the most likely histologic type of cancer causing these findings?
- A. Inflammatory
 - B. Infiltrating ductal
 - C. Infiltrating lobular
 - D. Lobular carcinoma *in situ*
 - E. Paget's disease
4. A 45-year-old woman is seen in clinic because of skin nodules on the upper portion of the breast and over the clavicle. One year ago, she underwent lumpectomy and sentinel node biopsy for stage IIA invasive ductal carcinoma, ER+, PR-, and HER-2/*neu*-. She then received a full course of whole-breast radiation with a boost to the tumor bed. After four cycles of cytotoxic chemotherapy, she was started on Tamoxifen by her oncologist and continues to tolerate this endocrine therapy well. Physical exam shows several clusters of firm nodules in the skin over the clavicle and along the upper portion of the left breast. Biopsy of one of these nodules shows metastatic breast cancer. What is the best treatment now?

- A. An aromatase inhibitor
- B. Cytotoxic chemotherapy
- C. Immediate mastectomy
- D. Radiation treatment to the affected area
- E. Trastuzumab

5. A 52-year-old woman comes to clinic because of a bloody nipple discharge. She has noticed spontaneous bloody nipple discharge from her left breast every 2 to 3 days for the last month. She has no pain and takes no medications. Menarche was at age 12. She has four children and was 22 years old when her first child was born. There is no family history of breast cancer. There are no palpable breast masses, but a small amount of bloody discharge can be expressed from the upper inner quadrant of the left nipple. A mammogram done earlier today was read as normal. Which of the following is the most definitive step in diagnosis?
- A. Breast MRI
 - B. Ductography
 - C. Duct excision
 - D. Cytology of the discharge
 - E. Additional mammographic views with focus on the retroareolar region

Answers and Explanations

1. Answer: C

High-risk screening and genetic counseling is the best option for this patient, not reassurance and observation, as she has multiple first- and second-degree relatives with breast cancer. A unilateral prophylactic mastectomy would not be appropriate for achieving risk reduction, as both breasts are at risk. Evidence from clinical trials has demonstrated successful chemoprevention with an approximately 50% reduced risk of breast cancer; however, no trials demonstrating the role of oral contraceptives in breast cancer prevention exist. Hysterectomy alone has not been associated with a reduced risk of breast cancer. For more information on this answer, please see the section on Clinical Presentation and Evaluation: Assessment of Breast Cancer Risk and Table 18-4.

2. Answer: B

Ultrasound is an adjunct to mammography that is useful to characterize palpable masses. The radiographic finding is discordant with suspicious clinical presentation; therefore, further diagnostic workup is required. Excisional biopsy without prior attempted needle biopsy can lead to suboptimal management of a breast cancer. Stereotactic biopsy can be performed only on a lesion demonstrated by mammography. A breast abscess is exquisitely tender and demonstrable by ultrasonography. For more information on this answer, please see the sections on Ultrasound and Evaluation of the Patient with a Breast Mass, and Figure 18-5.

3. Answer: C

Infiltrating lobular cancer often presents as described in this patient. It is frequently not apparent on mammogram because of weak desmoplastic response, low opacity, and lower likelihood to form calcifications. Inflammatory breast cancer will present with red edematous skin. Infiltrating ductal carcinoma will be hard with irregular borders and will usually be seen on mammogram and ultrasound. Lobular carcinoma *in situ* does not usually present as a mass. Paget's disease involves the nipple. For more information on this answer, please see the section on Histologic Types of Breast Cancer.

4. Answer: B

Cytotoxic chemotherapy should be started as soon as possible. An aromatase inhibitor is not indicated, because the patient failed hormonal treatment, with her cancer advancing while she was taking Tamoxifen. This is not a single-skin nodule but rather several clusters extending beyond the breast. Mastectomy may be considered, including excision of the entire area of the involved skin and possible skin graft, if she responds well to cytotoxic chemotherapy. The breast has already been radiated once and should not be radiated again. Trastuzumab is effective only in HER2 neu positive breast cancers. For more information on this answer, please see the section on Treatment of Recurrence and Metastasis.

5. Answer: C

MRI may have an emerging role in the evaluation of nipple discharge; however, it will provide as definitive and reliable a diagnosis as a tissue specimen. Likewise, cytology and ductography may not avoid the need for duct excision to confirm pathology. A significant percentage of patients with nipple discharge have no mammographic abnormalities. For more information on this answer, please see the section on Nipple Discharge.

Surgical Endocrinology

Arundhati Ghosh, Hadley E. Ritter, Benjamin C. James, and Abbey L. Fingeret

THYROID GLAND

ANATOMY

The thyroid gland is a butterfly-shaped gland that sits in the lower part of the neck, at approximately the level of the second tracheal ring. It has left and right lobes connected by a narrow bridge of tissue called the “isthmus” (Figure 19-1). The sternohyoid and sternothyroid muscles lie in front of the gland. The trachea, larynx, and esophagus lie deep to it, and on either side are the carotid arteries.

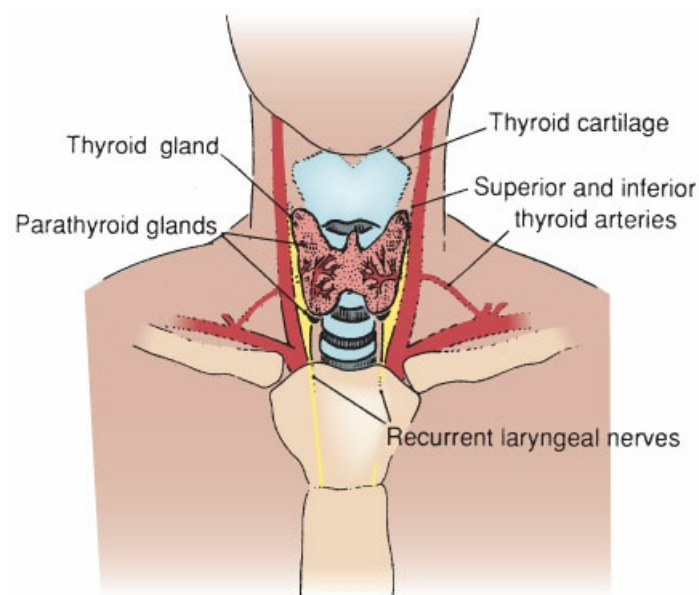

Figure 19-1 The thyroid gland.

The adult thyroid gland, weighing 10 to 20 g, is one of the most vascular organs in the body. The superior and inferior thyroid arteries, branches of the external carotid artery and the thyrocervical trunk, respectively, form the arterial supply. Venous drainage occurs through the superior, middle, and inferior thyroid veins. The recurrent laryngeal nerves that supply sensory and motor innervation to the larynx run alongside the inferior thyroid arteries, in the posterior aspect of the lobes. The parathyroid glands, typically four, lie on the posterior

aspect of the thyroid gland.

The gland is derived mainly from the endoderm. It appears at approximately 24 days after conception as a thickening on the floor of the pharynx at the site of the foramen cecum in the adult tongue. This endodermal thickening grows caudally, as the thyroglossal duct, into the neck, passing ventral to the embryonic hyoid bone and thyroid cartilage. The duct disappears by the 50th day of gestation but may persist anywhere along its migratory pathway as the pyramidal lobe of the thyroid, present in up to 50% of adults, or as a thyroglossal duct cyst. In addition, the ultimobranchial body, derived from the ectoderm, is the origin of the C cells of the thyroid gland.

PHYSIOLOGY

The thyroid gland has two distinct groups of hormone-producing cells. Follicular cells produce, store, and release thyroxine (T₄) and triiodothyronine (T₃), major regulators of the basal metabolic rate. Parafollicular cells, or C cells, secrete calcitonin, a hormone that has a minor role in maintaining calcium homeostasis.

Follicular cells capture iodide from the circulation and concentrate iodine to levels 30 times that found in circulation. The iodide (I⁻) is then oxidized to I⁺ or iodine (I⁰), catalyzed by the membrane-bound enzyme thyroid peroxidase. Thyroglobulin is a large-molecular-weight glycoprotein synthesized by the follicular cells and secreted into the extracellular storage space called the “follicle.” The tyrosine residues of thyroglobulin are iodinated by the I⁰ or I⁺ species, forming mono- and di-iodotyrosine, which then couple to form the iodothyronines T₃ and T₄. This iodinated thyroglobulin is the storage form of the thyroid hormones within the follicle (Figure 19-2). When thyroid-stimulating hormone (TSH) stimulates the thyroid gland, the iodinated thyroglobulin is transported back into the follicular cell by endocytosis. Here, it is hydrolyzed to T₃ and T₄, the active forms of the hormone, and released into the circulation. Eighty percent of the circulating hormone is T₄, but T₃, generated by the peripheral conversion of T₄ to T₃, is the most active form. Thyroglobulin itself is not released, except under pathologic conditions.

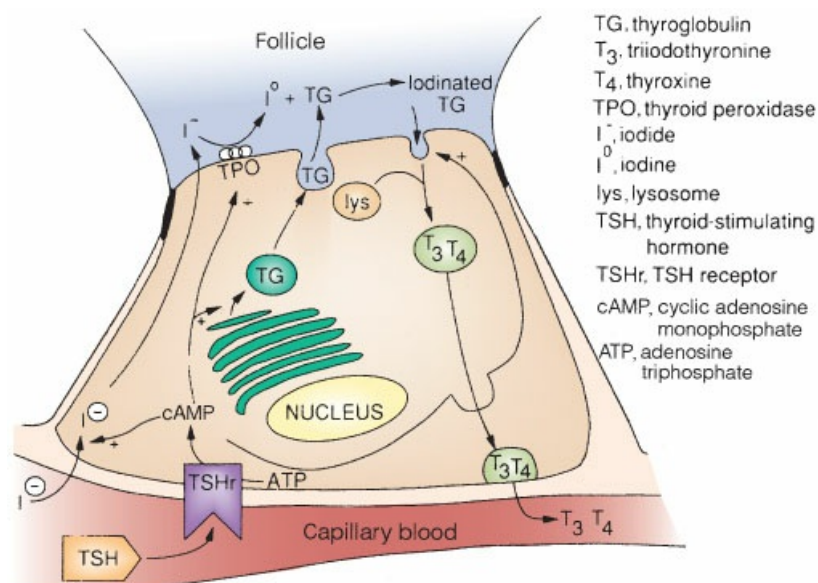

Figure 19-2 Iodinated thyroglobulin stored as thyroid hormones in the follicle.

TSH, derived from the anterior pituitary, controls follicular cell function. TSH stimulates the cell to increase thyroglobulin synthesis, increases iodide transport efficiency, and stimulates the thyroid to release T₃ and T₄. Thyrotropin-releasing hormone (TRH), secreted by the hypothalamus into the hypothalamic–pituitary portal venous system, increases TSH release. If excessive concentrations of T₃ and T₄ are present, however, a negative feedback system shuts off the secretion of TSH and probably TRH (Figure 19-3).

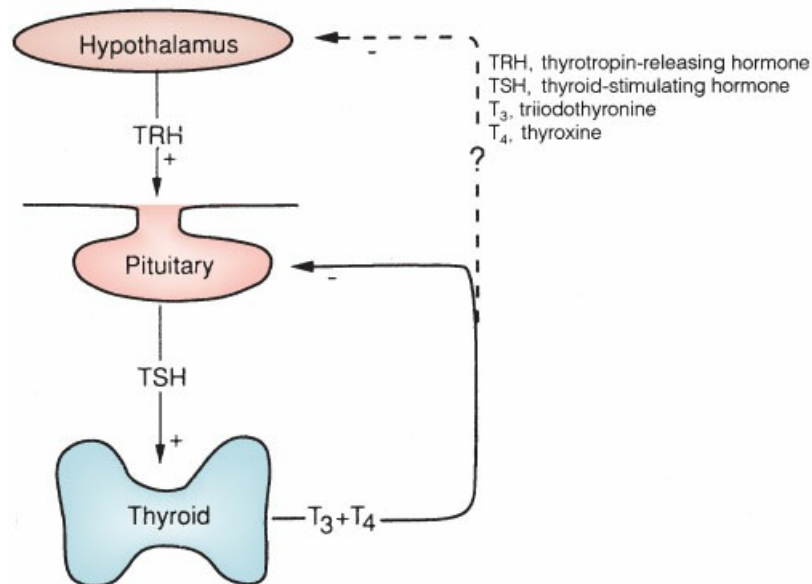

Figure 19-3 The hypothalamus–pituitary–thyroid axis.

The other hormone-producing cells in the thyroid are the parafollicular cells, or C cells. When these cells are stimulated by high-serum calcium levels, they secrete the hormone calcitonin, which inhibits osteoclast activity, decreasing the calcium level. Calcitonin secretion, also affected by serum estrogen and vitamin D levels, does not normally play a major role in regulating serum calcium levels. Its function probably is to protect the skeleton from excessive scavenging during times of high calcium demand (e.g., growth, pregnancy, lactation). The absence of calcitonin production (e.g., after total thyroidectomy) appears to have no demonstrable negative physiologic effect.

PATHOPHYSIOLOGY

Thyroid Nodule

Palpable thyroid nodules occur in about 4% of the US population. At autopsy, 50% of thyroid glands are noted to have one or more nodules. Thyroid nodules are often detected by the patients themselves, by the primary care provider during a routine physical examination (PE), or increasingly by radiographic tests such as neck ultrasound or computed tomography (CT) performed for some other indication. Only about 5% of thyroid nodules are cancerous. However, because of the prevalence of thyroid nodules in the general population, a clear strategy is required to evaluate nodules in order to rule out an underlying cancer.

Clinical Presentation and Evaluation

Evaluation must begin with a thorough history and physical (H&P) exam. History should include the

duration of the nodule, any increase in size or change over time, and the presence of symptoms. Symptoms can be caused by a compression of adjacent structures, especially in multinodular goiter with retrosternal extension, causing a feeling of choking and difficulty breathing or swallowing. Symptoms can also be caused by excess thyroid hormone levels such as heat intolerance, anxiety, or weight loss.

It is important to note that an H&P exam has a low accuracy in predicting thyroid cancer. Features that indicate a higher risk for cancer include rapid growth of the nodule, hoarseness, young age, a history of radiation exposure as a child, and a family history of thyroid cancer or thyroid cancer syndromes (multiple endocrine neoplasia [MEN] type 2, familial adenomatous polyposis).

The PE should include careful palpation of the entire thyroid gland and cervical lymph nodes. PE should determine whether a nodule is solitary or dominant in a multinodular goiter, the number and size of nodules, the consistency (soft, cystic, or hard), and the involvement of adjacent structures. PE findings that may indicate malignancy include a firm fixed mass and cervical lymphadenopathy. Indirect or direct laryngoscopy is indicated when there is hoarseness or when the signs and symptoms of local pain or invasion suggest malignancy.

Serum TSH and thyroid ultrasound are the initial steps for any patient with a thyroid nodule, whether clinically palpable or incidentally noted. If the TSH is low, suggesting a hyperfunctioning gland or nodule, a scintigram is the next step. If the TSH is high or normal and the nodule meets ultrasonic criteria for biopsy, fine-needle aspirate (FNA) is the next step (Figure 19-4).

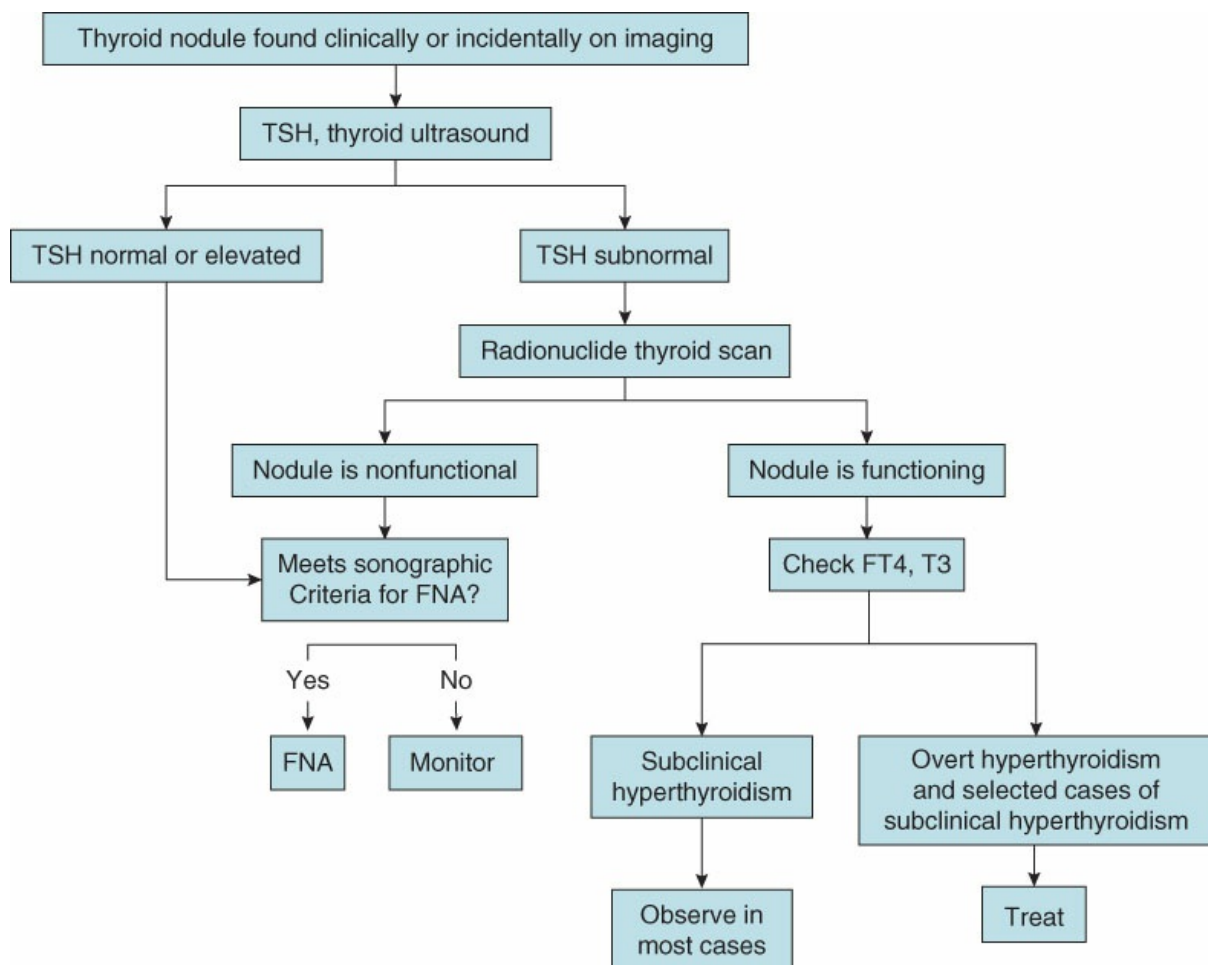

Figure 19-4 Initial evaluation of a patient with a thyroid nodule. FNA, fine-needle aspiration; FT4, free thyroxine; T3, triiodothyronine; TSH, thyroid-stimulating hormone. (Reproduced with permission from Ross DS. *Diagnostic approach to and treatment of thyroid nodules*. In: Post TW, ed. *UpToDate*. Waltham, MA: UpToDate.

Accessed on July 3, 2018. Copyright ©2018 UpToDate, Inc. For more information visit www.uptodate.com.)

Thyroid nodules that do not meet sonographic criteria for FNA are monitored with periodic ultrasonography. The frequency of evaluation, ranging from 6 to 24 months, depends upon the sonographic features of the nodules.

Ultrasound of the neck supplements PE findings. Ultrasound can determine the exact number and location of nodules, whether a nodule is cystic or solid, and detect enlarged or abnormal cervical lymph nodes. There are several ultrasound findings associated with a higher risk of cancer. These findings can help guide the selection of nodules for FNA.

FNA cytology is the critical next step and the single most important study in the evaluation of a thyroid nodule. FNA provides specific information about the cellular composition of a nodule, which is the basis for subsequent management decisions. It is an easy and safe outpatient procedure. A 25-gauge needle is commonly used to aspirate the nodular material, with or without local anesthetic, under palpation or ultrasound guidance.

FNA results fall under six major categories (Table 19-1):

Bethesda Class	Diagnostic Category	Cancer Risk (%)
I	Nondiagnostic (unsatisfactory)	5–10
II	Benign	0–3
III	AUS or follicular lesion of undetermined significance	10–30
IV	Follicular neoplasm (or suspicious for follicular neoplasm)	25–40
V	Suspicious for malignancy	50–75
VI	Malignant	97–99

AUS, atypia of undetermined significance; FLUS, follicular lesion of undetermined significance.

Data from Cibas ES, Ali SZ. The 2017 Bethesda system for reporting thyroid cytopathology. Thyroid. 2017;27:1341–1346; Haugen BR, Alexander EK, Bible KC, et al. 2015 American Thyroid Association Management guidelines for adult patients with thyroid nodules and differentiated thyroid cancer: the American Thyroid Association guidelines task force on thyroid nodules and differentiated thyroid cancer. Thyroid. 2016;26(1):1–133.

1. Nondiagnostic: The smear does not have the adequate number of follicular cells necessary to make a cytologic diagnosis.
2. Benign: usually colloid, adenomatous, or hyperplastic nodule, or autoimmune thyroiditis.
3. Follicular lesion or atypia of undetermined significance (FLUS or AUS): the presence of atypical cells or mixed micro and macrofollicular features.
4. Follicular neoplasm: microfollicular adenoma.

5. Suspicious for malignancy: Lesions have some features suggestive of, but not definitive for, thyroid cancer.
6. Malignant: This includes papillary thyroid cancer, medullary thyroid cancer, thyroid lymphoma, anaplastic cancer, and cancer metastatic to the thyroid gland.

Cytologic results showing FLUS/AUS or follicular neoplasm are often described as indeterminate. The risk of malignancy in a nodule with indeterminate FNA result is from 10% to 40%. If a repeat biopsy confirms the indeterminate result, the FNA can be further evaluated by advanced molecular testing. There are three options available for molecular testing:

1. Mutational analysis, which identifies molecular markers of malignancy (oncogenes)
2. mRNA genomic sequencing classifier, which measures the activity level of multiple genes within the thyroid nodule
3. mRNA gene expression combined with mutational analysis

These molecular tests have very high negative predictive values for malignancy. They allow for better risk stratification and reduce the need for diagnostic surgery. The tests are very expensive; their predictive value is dependent on the prevalence of cancer within any clinician's indeterminate nodule population. Therefore, the optimal use of these tests should be guided by clinical and local factors. Thyroid lobectomy for diagnosis is an alternative to molecular testing and may be preferred for symptomatic nodules.

Radionuclide thyroid scanning is of limited utility in the management of thyroid nodules, because no scan pattern is diagnostic of thyroid cancer, nor can scan findings exclude thyroid cancer. Radionuclide scanning may be of value in patients with nodular disease who are hyperthyroid if PE plus thyroid ultrasound leaves doubt about toxic adenoma versus toxic multinodular goiter.

Patients with a history of radiation exposure or a family history of one of the MEN syndromes should have serum calcium levels measured. Patients who have a relative with MEN2 syndrome should also have plasma metanephrines evaluated to screen for functional pheochromocytoma (PHEO). Medullary carcinoma is the only thyroid cancer that reliably expresses a tumor marker (calcitonin) measurable in the serum. Serum thyroglobulin levels may be elevated in follicular or papillary carcinomas, but not reliably so prior to thyroidectomy. Thyroglobulin levels may also be elevated in benign diseases, reducing its diagnostic significance.

Treatment

The optimal therapy for patients with thyroid nodules depends on whether the patient is symptomatic or not, the specific type of lesion, and most importantly, the FNA result and the possibility of malignancy (Figure 19-5).

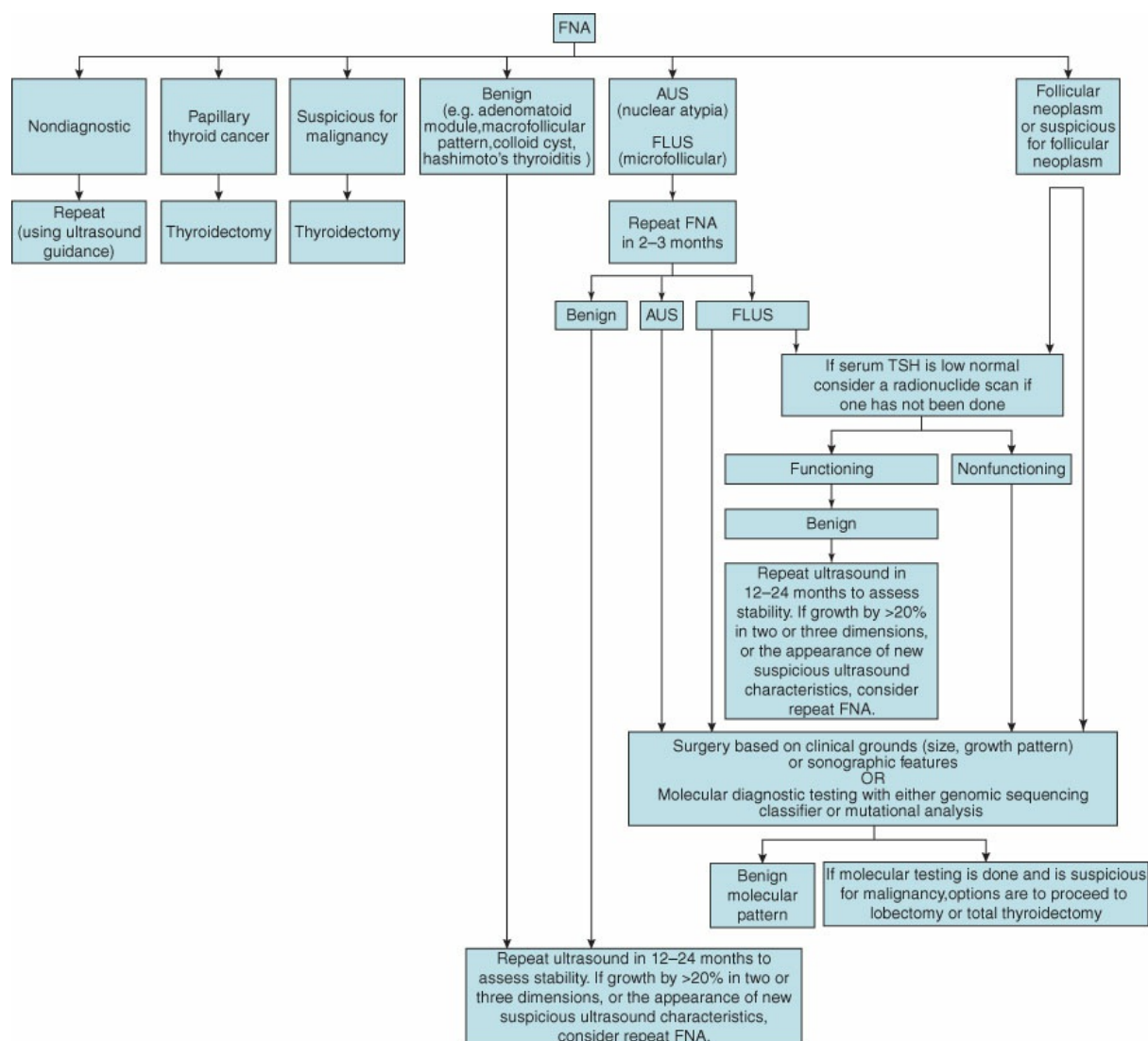

Figure 19-5 Management of thyroid nodules based upon results of fine-needle aspiration. AUS, atypical cells of undetermined significance; FLUS, follicular lesion of undetermined significance; FNA, fine-needle aspiration; TSH, thyroid-stimulating hormone. (Reproduced with permission from Ross DS. *Thyroid biopsy*. In: Post TW, ed. *UpToDate*. Waltham, MA: UpToDate. Accessed on July 3, 2018. Copyright ©2018 UpToDate, Inc. For more information, visit www.uptodate.com.)

1. **Nondiagnostic.** This is the second most common FNA result. Malignancy cannot be ruled out in the absence of an adequate number of follicular cells. Therefore, patients should have a repeat FNA in about 4 to 6 weeks, preferably under ultrasound guidance. If two repeat FNAs are nondiagnostic, the options are diagnostic surgery (usually thyroid lobectomy) or observation, depending upon the size of the nodule, the ultrasound features, and patient characteristics.
2. **Benign nodules.** This is the most common FNA result. Patients with benign nodules are usually followed without surgery. Thyroid suppressive therapy is not recommended. Periodic ultrasound is performed to monitor for growth in size or other changes in the nodule. Monitoring interval is 12 to 24 months initially and is increased or decreased thereafter on the basis of clinical progress. FNA is repeated if there is substantial increase in size or the appearance of suspicious ultrasound features, or if

new clinical symptoms arise.

3. Indeterminate nodule. For patients showing follicular neoplasm or repeat FNA result of FLUS/AUS, if available, the aspirate should be tested further using the various molecular markers. If molecular testing is not available, diagnostic surgery (usually thyroid lobectomy) is performed. Patients undergoing diagnostic lobectomy may require complete thyroidectomy, if high-risk thyroid cancer is found.
4. Suspicious for malignancy. Nodules in this category have a high risk of malignancy and are referred for surgery. Molecular testing is not indicated in this group.
5. Malignant nodule. These patients are all referred for surgery.

In performing lobectomy or total thyroidectomy, great care is taken to preserve the parathyroid glands and their blood supply. Occasionally, autografting of a parathyroid into the strap muscles is necessary if the glandular blood supply is injured during the procedure. Preservation of the recurrent laryngeal nerve and the external branch of the superior laryngeal nerve is also essential. Injury to the recurrent laryngeal nerve causes paralysis of the ipsilateral vocal cord, which becomes immobile in the paramedian position. The other cord may not be opposable, leaving the patient with a weak, breathy voice. Bilateral injury causes total loss of speech and airway control, and requires tracheostomy. Injury to the external branch of the superior nerve results in a loss of voice quality with deficits in high pitch and projection. Transient neurapraxia of the nerves is more common than permanent injury and usually resolves without sequelae. Bleeding into the operative bed can cause tracheal compression, even when the hematoma is small. The surgical wound should be opened up, at the bedside if necessary, to avert an airway emergency.

Hyperthyroidism

Hyperthyroidism is a syndrome that is caused by excessive secretion of the thyroid hormone. The most common cause is Graves' disease, or diffuse toxic goiter. Less commonly, hyperthyroidism is caused by one (toxic adenoma) or more (toxic multinodular goiter) hyperfunctioning nodules. History, PE, radionuclide scan, and thyroid ultrasound findings can differentiate these three etiologies of hyperthyroidism. A diffusely enlarged, soft gland with a homogeneously increased radionuclide uptake, with or without nodules, is seen in Graves' disease. A solitary nodule with increased uptake against a background of suppressed uptake in the remaining thyroid characterizes toxic adenoma. The features of toxic multinodular goiter are a diffusely multinodular gland, heterogeneous radionuclide uptake, and multiple nodules of varying sizes on ultrasonography.

The lifetime risk of hyperthyroidism is approximately 5% for women and 1% for men. Graves' disease occurs predominantly in young women (8:1 ratio). Toxic nodular goiter is more common in older women.

Graves' Disease

Clinical Presentation and Evaluation

Graves' disease (Robert J. Graves, Irish physician, 1797 to 1853) is a syndrome of diffuse goiter with hyperthyroidism, sometimes accompanied by eye disease or an infiltrative dermatopathy. The signs and symptoms are those of a hypermetabolic state as a result of excessive production of thyroid hormone (Table 19-2). The ophthalmologic effects of Graves' disease cover a continuum from a stare with lid lag, to proptosis,

to deformity of the periorbital tissues with optic nerve involvement and complete loss of vision.

TABLE 19-2 Symptoms and Signs of Hyperthyroidism

Central Nervous System	Cardiovascular and Respiratory Systems	Other Systems
Nervousness	Tachycardia	Lid lag
Restlessness	Palpitations	Proptosis or exophthalmos
Emotional lability	Arrhythmias	Ophthalmopathy
Fast speech	Dyspnea	Increased sweating
Fine tremor		Fatigue
		Weakness
		Hair loss
		Leg swelling
		Pretibial myxedema

Serum TSH levels in thyrotoxicosis can determine whether the hyperthyroidism is pituitary dependent or independent. A low level of TSH in the presence of high thyroid hormone levels establishes thyroid-dependent hyperthyroidism, the most common situation. An elevated TSH level is seen in pituitary causes. Patients with Graves' disease have circulating thyrotropin receptor autoantibodies (TRAb), or thyroid-stimulating immunoglobulin, which activate the TSH receptors on the follicular cells, stimulating the thyroid to generate and secrete thyroid hormone. The sensitivity to the negative feedback system that controls normal thyroid function is lost. Thus, TRAb causes excessive production of T3 and T4 and progressive hyperthyroidism and growth of the gland. The presence of TRAb in serum distinguishes the disorder from other causes of hyperthyroidism. The pathogenesis of the exophthalmos and the pretibial myxedema of Graves' disease is the result of an expression of TSH receptors by the retro-orbital and adipose tissues.

Treatment

There are three possible treatments for Graves' disease: (1) antithyroid drugs, (2) radioiodine ablation, and (3) surgical resection. All three modalities are effective and each has its side effects. The choice of therapy is determined by the severity of the hyperthyroidism and involves a thorough discussion between clinician and patient.

Thionamides interfere with the synthesis of thyroid hormones by inhibiting iodide organification and iodotyrosine coupling. They also reduce the rate of peripheral conversion of T4 to T3. Most patients need to continue taking the drug; remission rates are under 40%. Methimazole is the most commonly used thionamide, with longer duration of action and fewer side effects, but is teratogenic. Propylthiouracil is used during the first trimester of pregnancy. Side effects with propylthiouracil include hepatotoxicity and agranulocytosis. Beta blockers are used for initial symptom control in patients who are severely hyperadrenergic.

Radioiodine ablation is a safe and effective treatment. It is administered as an oral formulation of Sodium

I-131. A second and even a third dose may be necessary. Over a period of 5 to 10 years, 50% to 70% of patients develop hypothyroidism. Long-term follow-up of patients suggests that radiation exposure does not appear to cause injury to the parathyroids, agranulocytosis, or secondary thyroid cancer. Subsequent neck exploration shows minimal, if any, residual thyroid tissue. Radioiodine ablation is contraindicated in pregnant or lactating women, those who desire immediate childbearing, or in patients with significant orbitopathy. External-beam radiotherapy plays no role in the treatment of hyperthyroidism.

Total thyroidectomy provides rapid control of the disease and eliminates exposure to radioactivity, which some patients may prefer. Surgery is indicated in patients who are allergic to thionamides, are noncompliant, and have contraindications to, or are unwilling to get, radioiodine ablation. Patients with severe hyperthyroidism, significant orbitopathy, and very large goiters or nodular thyroid disease are also suitable candidates.

None of the antithyroid therapies significantly affects the exophthalmos or pretibial myxedema that is associated with Graves' disease. These manifestations may respond to local or systemic cortisol treatment, and external-beam radiation therapy is occasionally used for severe ophthalmopathy. However, stabilization and regression of these signs and symptoms are reported most consistently after total thyroidectomy. This effect is thought to occur by lessening the generalized autoimmune response by removing all thyroid tissue.

Toxic Adenoma

Toxic adenoma is a solitary tumor of the thyroid gland that produces excessive amounts of thyroid hormone and causes clinically overt hyperthyroidism. Malignancy in a toxic nodule is rare. The hyperthyroidism is similar to that seen in Graves' disease. However, patients do not have associated ophthalmopathy or pretibial myxedema because toxic adenoma is not an autoimmune phenomenon such as Graves' disease.

Clinical Presentation and Evaluation

Serum thyroid hormone levels show high T3 and T4 and suppressed TSH, consistent with an autonomous thyroid source of the excessive thyroid hormone production. Unlike the goiter in Graves' disease, the thyroid gland is normal or small, with a palpable nodule that is "hot," or functional, on thyroid scan.

Treatment

The initial treatment is similar to that for Graves' disease, but definitive treatment depends on surgery because resolution after treatment with thionamides is rare. After preoperative preparation, usually with propranolol or one of the thionamides, the lobe with the "hot" nodule is excised by thyroid lobectomy and isthmusectomy. Surgery is also the optimal therapy for a toxic multinodular goiter (Plummer's disease). Total thyroidectomy is indicated, especially if the goiter is large and associated with symptoms such as compression. In general, radioactive iodine ablation is not considered appropriate therapy for toxic adenoma or Plummer's disease. Although the overactive thyroid elements can be ablated, recurrence is more common than with Graves' disease because of the intrinsic autonomy of the thyroid tissue.

Thyroid Carcinoma

Thyroid cancer represents 3.4% of all new cancer cases in the United States. The annual incidence and death rates are 14.2 and 0.5 people per 100,000 people. It is three times as common in women as in men, occurring

primarily in those who are 25 to 65 years of age. The incidence of thyroid cancer, especially papillary carcinoma, has increased almost 2-fold over the last decade for reasons not fully understood. Thyroid cancers can arise from any of the cells that make up the gland. Follicular cells give rise to well-differentiated thyroid cancers, papillary and follicular varieties. Parafollicular cells give rise to medullary carcinoma, and lymphoid cells give rise to lymphoma. Hürthle cell or oxyphil cell tumors are a variant of follicular neoplasms and arise from follicular cells. When analyzed by electron microscopy and immunohistochemistry, anaplastic tumors appear to arise from follicular cells, although they have dedifferentiated to the point that they are no longer recognizable as such by light microscopy.

Treatment

Surgery is the therapy of choice for differentiated thyroid cancer (papillary and follicular). The extent of the disease including tumor size, extrathyroidal extension, lymph node involvement, patient's age and comorbid conditions determines the extent of surgery: lobectomy or total thyroidectomy. Cervical lymph node status should be evaluated in all patients by preoperative ultrasound. Selected patients with locally advanced disease may undergo further imaging. Patients with evidence of lymph node metastasis from thyroid cancer, confirmed by FNA, undergo a therapeutic neck dissection (central and lateral compartments) at the time of thyroidectomy.

Following surgery, patients with high and intermediate risk for recurrence receive radioactive iodine treatment. Several risk stratifications systems are available to assess the risk of residual and recurrent disease. The American Thyroid Association system is commonly used.

Thyroid cancer cells are to some degree TSH dependent. Most patients receive postoperative thyroid hormone replacement therapy to maintain TSH at low normal range, to avoid the potential trophic effect of this hormone on cancer cells. High-risk patients, or those with structural recurrence or incomplete response to therapy, receive doses of levothyroxine to suppress the TSH below normal range.

After completion of treatment, patients are monitored for residual or recurrent disease using neck ultrasound, TSH, and serum thyroglobulin if total thyroidectomy was performed. The frequency of monitoring and need for additional imaging is based on the initial risk stratification and response to treatment. The prognosis for papillary and follicular tumors is generally good, and the disease seldom shortens life expectancy.

Papillary Carcinoma

Papillary carcinoma is the most common thyroid malignancy in the United States, accounting for approximately 80% to 90% of cases.

Clinical Presentation and Evaluation

Papillary cancers usually present as nodules, detected on routine PE or incidentally noted on imaging. FNA is usually diagnostic. Characteristic cytologic features on FNA include cytoplasmic pseudoinclusions, nuclear grooves, and psammoma bodies (concentric layers of calcium found in stalk formations that give this cancer its name). Tumors with a mix of papillary and follicular features on FNA (follicular variant of papillary carcinoma) are classified with the papillary cancers because they have similar biologic behavior.

Treatment

Surgery is the primary mode of therapy followed by radioactive iodine therapy when indicated. Metastatic disease to regional lymph nodes is common in patients with papillary thyroid cancer. Palpable nodal disease is present in approximately 5% to 10% of patients; and up to 30% of patients on preoperative neck ultrasound. Patients with known nodal disease at the time of presentation undergo total thyroidectomy with therapeutic neck dissection of the central or lateral compartment. However, there is no role for routine prophylactic neck dissection in patients presenting without nodal disease. It is selectively offered to high-risk patients with large tumors and extrathyroidal extension.

Papillary cancers grow slowly and most patients have an excellent prognosis even in the presence of metastatic involvement of lymph nodes at the time of presentation. Poor prognosis is associated with male sex, age older than 55 years, a primary tumor larger than 4 cm, less well-differentiated cells, and locally invasive or distant metastatic disease.

Follicular Carcinoma

Follicular carcinoma is the second most common thyroid cancer, accounting for 5% to 10% of cases. It is more common in iodine-deficient areas of the world. Compared with papillary carcinoma, it is more common in older patients and has a more aggressive clinical course.

Clinical Presentation and Evaluation

Patients typically present with a thyroid nodule. On FNA, follicular carcinomas have a monotonous, relatively uniform appearance of micro follicles, without the more complex papillations seen in papillary carcinoma. FNA cytology alone cannot distinguish between adenoma and carcinoma. The actual diagnosis requires histologic evaluation of a surgical specimen for capsular and/or vascular invasion. FNA specimens are often indeterminate, classified as follicular neoplasm or FLUS. Molecular testing may allow avoidance of diagnostic surgery in this patient population.

Treatment

Surgery is the primary treatment option, followed potentially by radioactive iodine therapy and thyroid suppression, as described earlier. Metastases are usually hematogenously disseminated to lung and bone. These lesions may concentrate iodine and be amenable to radioiodine therapy after the thyroid gland is removed. Lymph node metastases are uncommon. Follicular carcinomas also grow slowly, and the prognosis is good for younger patients with small, minimally invasive tumors. Poor prognostic indicators include age older than 55 years, local invasion to contiguous neck structures, and distant metastases.

Medullary Carcinoma

Medullary thyroid carcinoma (MTC) is a neuroendocrine tumor of the C cells of the thyroid gland and constitutes <5% of all thyroid cancers. Calcitonin production is a characteristic feature. Most MTCs are sporadic in nature. Approximately 20% have a genetically transmitted, autosomal dominant inheritance pattern associated with MEN 2 syndrome, discussed later. Patients with MTC have a worse prognosis than patients with well-differentiated papillary or follicular carcinoma; only 50% of patients survive 10 years.

Clinical Presentation and Evaluation

The usual presentation is an older patient, typically in the fourth to sixth decades of life, with a solitary thyroid nodule. Clinically detectable cervical lymph node involvement is common at presentation. Patients may also present with signs of invasion (hoarseness or dysphagia) or with distant metastases. Patients with advanced disease may present with diarrhea or facial flushing because of hormonal secretion by the tumor.

The diagnosis is usually suspected on FNA. Further evaluation includes measurement of serum calcitonin, carcinoembryonic antigen, and genetic testing for Rearranged during Transfection (RET) mutations and biochemical evaluation for coexisting tumors, especially pheochromocytoma.

Treatment

Medullary cancer without obvious lymph node metastases requires total thyroidectomy and central lymph node dissection. Its tendency to have early lymph channel and blood-borne metastasis and its worse overall prognosis warrant an aggressive approach. Modified radical lymph node dissection is performed if there is lymph node involvement in the posterior compartment.

Anaplastic Carcinoma

Anaplastic carcinoma of the thyroid gland is an extremely aggressive neoplasm. It arises from the follicular cells, but is nearly totally dedifferentiated. Surgical resection does not appear to improve the outcome but can provide palliative airway relief. The prognosis is dismal. Chemotherapy and external-beam radiation therapy are equally ineffective. Patients are considered to have Stage IV disease at presentation, and few survive longer than 2 years.

Lymphoma

Lymphoma can present as a thyroid mass lesion and is treated similarly to lymphoma that presents at other sites. To distinguish a lymphoma from florid Hashimoto's thyroiditis, a core needle or open biopsy may be necessary and may aid tumor identification intraoperatively.

PARATHYROID GLANDS

ANATOMY AND MORPHOLOGY

Normal parathyroid glands are yellow-brown, ovoid, fatty glands that are usually positioned on the posterior aspect of the thyroid gland. Each gland normally weighs 30 to 50 mg and measures about 5 mm in its greatest dimension. Most adults have four glands; however, 10% to 15% can have additional normal-sized glands or additional parathyroid "rests" from fragmentation of the glands during development. The embryologic development also determines the position of the parathyroid glands. The superior parathyroid glands develop from the fourth branchial pouches, whereas the inferior parathyroid glands develop from the third branchial pouches and migrate caudally together with the thymus. Arterial supply is normally from inferior thyroid artery branches, and venous drainage is to the internal jugular, subclavian, and innominate veins. The superior glands generally lie posterior and lateral to the recurrent laryngeal nerve and superior to the inferior thyroid artery. The inferior glands are typically anterior and medial to the recurrent laryngeal nerve between the inferior thyroid pole and the superior aspect of the cervical thymus at the thyrothymic ligament. Any of the parathyroid glands can be ectopically positioned because of alterations in migration during embryologic

development, although inferior glands are more often ectopic because of the longer path of migration. Ectopic locations are still along the path of migration often associated with other structures that develop with the third and fourth branchial pouches. These locations include the carotid sheath, intrathyroidal, retrotracheal, or retroesophageal, and the superior mediastinum (see Figure 19-2). As parathyroid glands pathologically enlarge, they become darker brown, firm, and less fatty.

PHYSIOLOGY AND PATHOPHYSIOLOGY

The parathyroid glands are the sole source of parathyroid hormone (PTH), an 84-amino-acid peptide. Plasma PTH is rapidly cleaved into active N-terminal and inactive C-terminal fragments. The active fragment half-life is about 3 minutes compared with about 18 hours for the C-terminal fragment. This allows rapid and tight control of serum calcium levels. This characteristic is also used in parathyroid surgery to be able to confirm adequate excision by testing the change in intraoperative PTH levels. PTH is closely related to serum calcium levels through a sensitive, rapid, inverse feedback loop. Hypocalcemia stimulates PTH secretion and hypercalcemia inhibits PTH secretion. Dysregulation of this feedback system with autonomously secreted PTH is the basis of primary and tertiary hyperparathyroidism. Other major regulators of calcium homeostasis are renal calcium excretion, bone turnover, intestinal calcium absorption, and vitamin D. Secondary factors include magnesium and calcitonin. Serum magnesium usually fluctuates with serum calcium in an inverse relationship with PTH, but severe hypomagnesemia paradoxically inhibits PTH secretion. Therefore, hypomagnesemia must be corrected when it coexists with hypocalcemia. Calcitonin is produced in the parafollicular cells of the thyroid. High-dose calcitonin inhibits osteoclastic bone reabsorption, but the physiologic role of calcitonin in calcium homeostasis is unclear and does not significantly affect serum calcium levels.

The summary effect of PTH is to increase serum calcium levels to a normal level.

This is achieved by three distinct mechanisms:

1. Directly affects the kidney to increase calcium resorption and increase phosphate clearance.
2. Directly mobilizes calcium from bone and stimulates osteoclast activation and bone reabsorption.
3. Indirectly increases gastrointestinal calcium absorption by stimulating 1 α -hydroxylase activity of vitamin D production to produce 1,25-dihydroxy-cholecalciferol, which directly enhances gastrointestinal absorption of calcium (Figure 19-6).

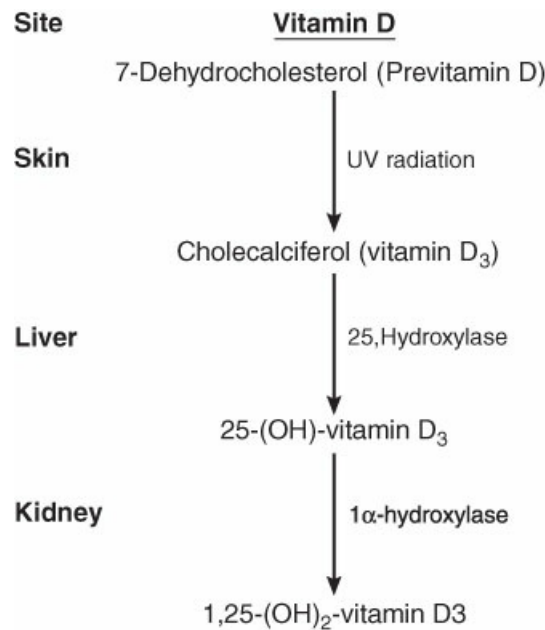

Figure 19-6 Vitamin D synthesis.

Vitamin D is fat-soluble and is formed in three steps. Previtamin D converts to cholecalciferol when skin is exposed to sunlight. Cholecalciferol undergoes 25-hydroxylation in the liver. Renal hydroxylation, catalyzed by 1 α -hydroxylase, yields the most active form: 1,25-dihydroxy-cholecalciferol (1,25 (OH)₂-D₃). Low vitamin D levels increase PTH secretion and thereby increase 1 α -hydroxylase activity. Once normal calcium levels are achieved, calcium negatively feeds back to decrease PTH secretion. 1,25 (OH)₂-D₃ has slight inhibitory function on PTH, but PTH secretion is not influenced by serum phosphate levels.

Primary Hyperparathyroidism

In primary hyperparathyroidism (PHP), the inverse relationship between PTH and serum calcium is disturbed by one or more parathyroid glands autonomously secreting PTH, and the negative feedback loop is lost. Although calcium may be elevated or remain within upper normal limits, PTH is elevated relative to the serum calcium level. Serum phosphate is often low and renal function is normal. PHP may be caused by parathyroid adenoma (85%), parathyroid hyperplasia (15%), or parathyroid carcinoma (<1%). PTH secretion is increased and the homeostatic set point for calcium is reset at a higher value in all three conditions. By exerting its normal effects as listed earlier, excess PTH secretion leads to increased gastrointestinal calcium absorption, increased urinary calcium excretion, and net bone loss. Adenoma refers to one or two enlarged glands and is a benign process. Because of the softness and mobility of parathyroid glands, the abnormal gland is rarely palpable preoperatively. Typical adenomas measure about 1 to 2 cm in size and weigh 500 to 1,000 mg. Hyperplasia, or multiglandular disease, is diagnosed when all glands are grossly abnormal. Hyperplasia is also a benign process affecting all glands, but gland enlargement is usually asymmetric. PHP from hyperplasia is most often sporadic but may be inherited, either alone or as part of a MEN syndrome.

Secondary and Tertiary Hyperparathyroidism

Secondary hyperparathyroidism most often occurs in renal failure patients. Impaired glomerular filtration

causes phosphate retention and decreased serum calcium levels. Reduced functional renal mass is available to hydroxylate 25-OH-vitamin D. The resultant lower 1,25-dihydroxy-vitamin D levels lead to lower gastrointestinal absorption of calcium and further hypocalcemia. PTH secretion by all glands is stimulated to restore calcium and phosphorous homeostasis. Continued nephron loss produces chronic overstimulation of PTH secretion, elevated PTH levels, parathyroid hyperplasia, and hyperphosphatemia (Figure 19-7). The multiple abnormalities in calcium, phosphate, and vitamin D metabolism have extremely deleterious effects on bone mineralization and may also lead to soft-tissue calcium deposition and damage such as tendon rupture or skin necrosis. Secondary hyperparathyroidism can also occur because of low vitamin D levels or low calcium absorption related to nutritional deficiencies (e.g., malabsorptive disorders, bariatric surgery, obesity) or a lack of sun exposure. An important role for vitamin D is emerging in cardiovascular health, malignancy, and autoimmune disorders, yielding upward revisions of existing normal ranges and dietary recommendations.

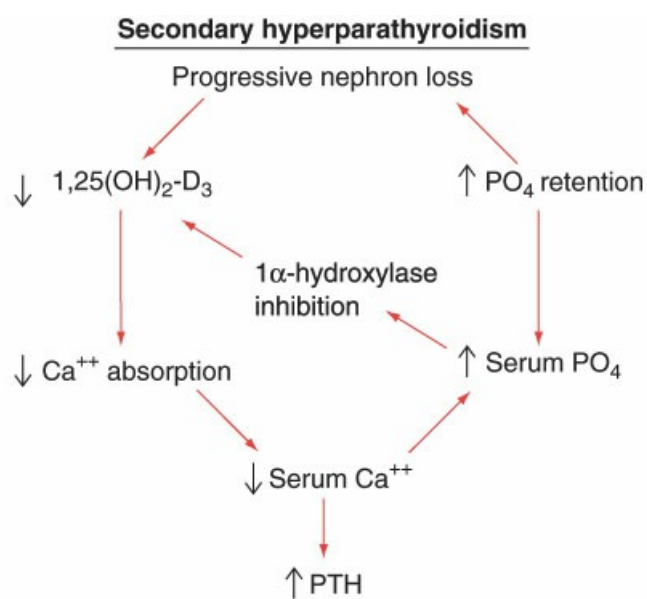

Figure 19-7 In secondary hyperparathyroidism, progressive nephron loss leads to phosphate retention, decreased calcium absorption, inhibition of 1 α -hydroxylase, and decreased activation of vitamin D. These factors lead to decreased serum calcium and increased secretion of PTH. PTH, parathyroid hormone.

In tertiary hyperparathyroidism, the hyperplastic glands in a patient with secondary hyperparathyroidism becomes an autonomous producer of PTH after the chronic stimulation of the glands from the secondary etiology has resolved. Once the secondary cause is treated, the parathyroid glands continue to overproduce PTH. In patients with renal disease, most patients are identified with tertiary hyperparathyroidism when their PTH levels remain high despite successful renal transplantation. The remaining patients are those who remain on dialysis and spontaneously progress from secondary to tertiary hyperparathyroidism, usually marked by the onset of hypercalcemia. Tertiary hyperparathyroidism behaves in most ways like PHP from hyperplasia.

Clinical Presentation and Evaluation

Historically, patients with PHP have classically presented with the complaints suggested in the mnemonic, “stones, bones, groans, moans, and psychiatric overtones.” Most patients developed urolithiasis (“stones”) or bone diseases including bone resorption with cyst (osteitis cystica) and brown tumor formation (“bones”). Less

commonly seen were abdominal pain from peptic ulcers or pancreatitis (“moans”), diffuse joint and muscle pains, fatigue and lethargy (“groans”), and neuropsychiatric abnormalities including depression or worsening psychosis (“psychiatric overtones”).

Currently, most patients with PHP are found when unrelated laboratory testing reveals incidental hypercalcemia. The most common cause of outpatient hypercalcemia is PHP, and the most frequent source of inpatient hypercalcemia is malignancy, either via paraneoplastic syndrome, primary bone malignancy, or bony metastases. Additional causes include medications (e.g., hydrochlorothiazide, lithium, calcium supplements), inherited hypercalcemia syndromes, and sarcoidosis (Table 19-3).

TABLE 19-3 Differential Diagnosis of Hypercalcemia

Diagnosis	PTH	PTHrP
Primary hyperparathyroidism	High	Low
Tertiary hyperparathyroidism	High	Low
Familial hypercalcemic hypocalciuria	High, normal, or low	Low
Lithium therapy	High or normal	Low
Paraneoplastic syndrome (humoral hypercalcemia of malignancy)	Low	High
Osteolytic metastases	Low	Low
Multiple myeloma	Low	Low
Drug-induced hypercalcemia ^a	Low	Low
Granulomatous disease	Low	Low
Hypervitaminosis D	Low	Low
Milk-alkali syndrome	Low	Low
Nonparathyroid endocrine disease	Low	Low
Immobilization	Low	Low
Idiopathic	Low	Low

^aExcept lithium induced; see text.

PTH, parathyroid hormone; PTHrP, parathyroid hormone–related peptide.

History taking should target the classic complaints of PHP, but also the now more common, poorly defined constitutional or neuropsychiatric symptoms such as a reduced sense of well-being, fatigue, insomnia, malaise, lack of mental clarity, or behavioral changes. Negative drug and family histories, plus negative system reviews focused on the most common occult malignancies, support a working diagnosis of sporadic PHP. Further workup begins by assessing the relationship between calcium and PTH, as well as assessing vitamin D and renal function. These should be drawn simultaneously. Standard PTH assays measure the whole PTH peptide by double antibody techniques and are known as “intact” or “biointact” assays (Figure 19-8). Table 19-3 lists diseases associated with hypercalcemia arranged into those associated with or without elevated PTH. Elevated intact PTH plus hypercalcemia occurs only with primary and tertiary hyperparathyroidism,

familial hypercalcemic hypocalciuria (FHH), vitamin D deficiency, or lithium-induced hypercalcemia. Urinary calcium and serum vitamin D levels may help differentiate among the causes of increased PTH. FHH is a very rare autosomal dominant asymptomatic disease with lifetime elevated calcium levels and additional affected family members. Distinguishing PHP from FHH is necessary prior to surgical intervention, because patients with FHH will not benefit from surgery. Urinary calcium excretion should be obtained to differentiate this patient population. A genetic analysis for FHH mutations in the calcium-sensing receptor should be done to confirm the diagnosis.

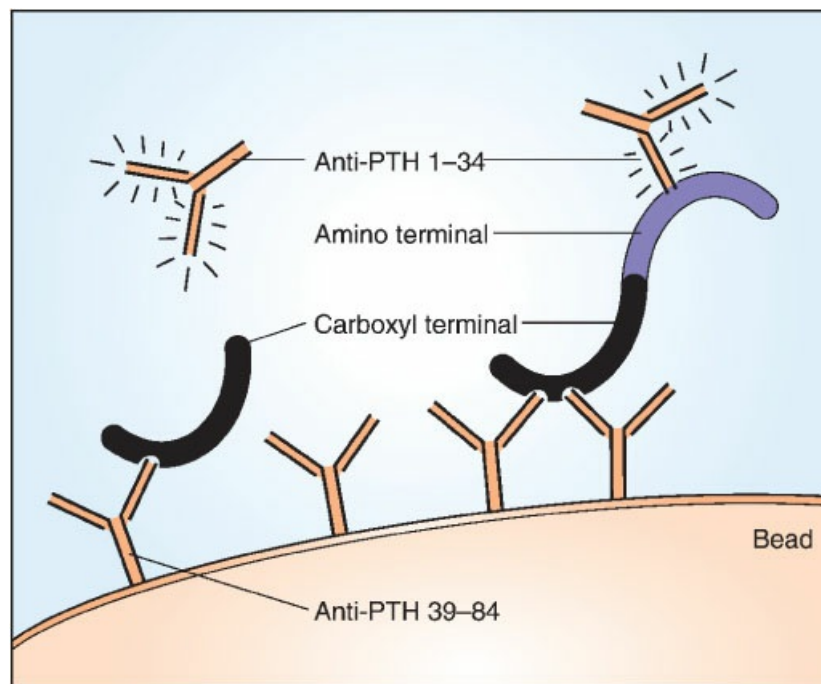

Figure 19-8 Intact parathyroid hormone (PTH) assay. An antibody recognizing PTH 39–84 binds carboxyl fragments in the midpoint and C-terminus of the molecule. A second antibody recognizes the amino terminal region of PTH (1–34).

Malignancy can also cause hypercalcemia, but will not cause an elevated PTH, except for a parathyroid cancer. Obtaining a serum parathyroid hormone–related peptide (PTHrP) level might be useful when occult malignancy is a concern and the PTH level is suppressed, indicating a paraneoplastic syndrome. The most common malignant causes of hypercalcemia are bronchial squamous cell carcinoma, bone destruction by primary cancers (e.g., multiple myeloma), or lytic bony metastases causing hypercalcemia without PTHrP elevation (Table 19-3). Vitamin D analogs are secreted by some tumors (e.g., lymphoma) and can produce hypercalcemia without PTH or PTHrP elevations.

Increased activation of 25-OH-vitamin D by macrophages in granulomatous lesions (e.g., sarcoidosis) can lead to hypercalcemia without increased PTH or PTHrP. A normal chest radiograph makes sarcoidosis unlikely. Lithium appears to interfere with the calcium-PTH feedback loop; a history of bipolar disorder or a therapeutic lithium level should point to this possibility.

Secondary hyperparathyroidism is present to some degree in most end-stage renal disease patients. Intact PTH levels are often elevated, but serum calcium is usually normal. An elevated serum calcium level raises

concern for tertiary disease. Serum phosphorus and creatinine are increased, whereas vitamin D levels are often low. PTH fragments, especially C-terminal ones, have prolonged half-lives and are increased in chronic renal failure. Typical manifestations of disease are bone pain, soft-tissue calcifications with calcinosis or uremic calcific arteriolopathy, and pruritus.

Treatment

Medical

Acute, severe hypercalcemia is managed by large-volume saline infusion to restore intravascular volume and to initiate a saline diuresis, which in turn triggers calciuresis. Loop diuretics (e.g., furosemide) are used adjunctively. Drugs may be added to decrease bone turnover (e.g., bisphosphonates, calcitonin). Acute dialysis is rarely required. Treatment directed at any underlying malignancy or other precipitating condition is added where appropriate (e.g., glucocorticoids for sarcoidosis).

Currently, there is no definitive medical treatment for primary or tertiary hyperparathyroidism. Bisphosphonates (e.g., alendronate) and selective estrogen receptor modulators (e.g., raloxifene) can help slow down and sometimes prevent bone loss. Because these drugs are relatively ineffective in primary and tertiary hyperparathyroidism, they are generally reserved for patients who have prohibitive operative risk. For end-stage renal disease patients, improved techniques of dialysis, vitamin D supplements, and effective oral phosphate binders have markedly enhanced the medical control of secondary hyperparathyroidism and reduced the incidence of significant bony disease. Cinacalcet, a calcimimetic that lowers calcium by activating the calcium-sensing receptor, is available for use in secondary disease, but is ineffective for primary or tertiary disease.

Surgical

For patients with objective symptoms or signs of PHP (e.g., urolithiasis, osteoporosis, or fragility fractures), operation is clearly indicated. In the absence of major, life-limiting comorbidities, patients with metabolic derangements caused by PHP are also best served by surgery. Operative indications for patients with no or minimal symptoms are somewhat less clear. Outcome data are confounded by the overlap between the constitutional symptoms of PHP and the aches and pains of aging. However, today's less-invasive parathyroid operations offer a low-risk, lower-cost procedure with rapid convalescence. When compared with the inconvenience and cost of observation with serial metabolic evaluations and the inherent risks of prolonged hyperparathyroidism, surgery is increasingly being recommended for minimally symptomatic patients. Patient selection criteria for parathyroidectomy as developed by the National Institutes of Health include asymptomatic patients <50 years of age, signs of renal impairment, urolithiasis, and bone loss, and a calcium level greater than the one above the upper limit of normal (Table 19-4).

TABLE 19-4 NIH Criteria for Parathyroidectomy

Age <50 or any age with any of the following:

Nephrolithiasis

Osteitis fibrosa cystica

Serum calcium >1.0 mg/dL above reference range (typically >11.2)
Hypercalciuria (>400 mg/d)
Bone mineral density T score reduced by >2.5 SD measured at one or more sites
Creatinine clearance reduced by 30% compared with age-matched normal range
History of an episode of life-threatening hypercalcemia
Neuromuscular symptoms: documented proximal weakness, atrophy, hyperreflexia, and gait disturbance

NIH, National Institutes of Health; SD, standard deviation.

For end-stage renal disease patients, renal transplantation remains the most effective long-term treatment for both renal disease and secondary hyperparathyroidism. Subtotal parathyroidectomy is indicated for ongoing bone loss, soft-tissue calcifications, or severe pruritus, particularly for patients who are not transplant candidates. Parathyroidectomy is occasionally indicated for patients on lithium who develop hypercalcemia and who cannot be managed with alternate medications.

Although most surgeons use preoperative localization studies to help guide the type of operation, the decision to operate should be made on the biochemical diagnosis of the disease and the patient's indications for an operation. The goal of any parathyroid operation is to remove any abnormal glands while leaving the appropriate amount of functional parathyroid tissue.

Classic four-gland exploration for sporadic PHP includes visualization of all cervical glands, characterization of the disease by the surgeon on the basis of operative observations of uniglandular adenoma or multiglandular hyperplasia, and resection of sufficient parathyroid tissue to restore long-term eucalcemia while not creating hypoparathyroidism. This is appropriate for all patients. Exploration is typically performed under general anesthesia, although some patients are candidates for cervical block and heavy sedation. Single-gland resection is performed for adenoma; hyperplasia is most often treated by subtotal (three and one-half gland) resection. Familial syndromes (see MEN) introduce other considerations, and alternatives such as total parathyroidectomy with autotransplantation and cryopreservation of excised tissue are often performed. Cervical thymectomy is also appropriate in hyperplasia to remove any parathyroid "rests" that can be associated with the thymus. This can be done through a small incision and is most often confirmed to be an adequate excision with intraoperative PTH (ioPTH) assay monitoring.

Directed operative strategies, also known as minimally invasive, focal or targeted, are applicable, but only to localized sporadic PHP. If an abnormal parathyroid gland can be identified preoperatively to guide the surgeon to the appropriate side of the neck, that gland can be removed, with no additional dissection of the other glands. Preoperative localization may be performed using ultrasonography with sestamibi radionuclide scanning or four-dimensional CT. One unique benefit of ultrasound is to identify intrathyroidal parathyroid glands as well as rule out coexisting thyroid pathology that may need attention at the same operation.

For the minimally invasive focused ioPTH-directed strategy, a peripheral blood is drawn for ioPTH assay, which is an intact PTH assay modified to shorten the turnaround time to 20 minutes. A limited incision is made sufficient to expose and excise the preoperatively localized abnormal parathyroid gland. Serial blood samples for ioPTH are drawn after excision for comparison with a baseline drawn after anesthetic induction. An ioPTH level at 10 minutes post excision that has fallen into the normal range and has declined by >50%

from baseline indicates sufficient parathyroid resection to restore long-term eucalcemia. Ideally, the level has also fallen into the normal reference range. Time criteria may be modified when PTH degradation kinetics are impaired (e.g., renal disease). Failure of the ioPTH level to drop appropriately necessitates continued neck exploration to evaluate the remaining glands.

With either a four-gland exploration or a directed parathyroidectomy by either method, most patients can be discharged in 24 hours or less. Minimal analgesics are required, and convalescence is typically brief. Patients are sometimes discharged on calcium supplements to be weaned as outpatients, depending upon surgeon preference and the patient's access to urgent health care. Most patients are total-body depleted of calcium despite elevated serum levels. Short-term calcium supplements are not uncommon.

Parathyroid cancer is quite rare and may be suspected preoperatively with critically high calcium levels and suggestion of invasion on imaging, or intraoperatively by adjacent tissue invasion. Operation includes resection of the primary tumor and the ipsilateral thyroid lobe plus adherent soft tissue and regional lymph nodes. For parathyroid cancer diagnosed postoperatively on the basis of final histopathology only, reoperation is generally not indicated. Serum calcium and PTH levels are followed in parathyroid cancer patients to detect recurrences. There is no effective adjuvant radiotherapy or chemotherapy. Recurrences are treated by medical control of hypercalcemia plus cinacalcet and by resection of tumor whenever feasible.

Because secondary hyperparathyroidism is always multiglandular, at least subtotal parathyroidectomy (of three and one-half glands) should be performed. Total parathyroidectomy with autotransplantation is preferred by some surgeons. Published results are similar for both procedures. More recently, some surgeons have employed total parathyroidectomy without autotransplantation, because patients often have residual rests of cervical parathyroid tissue that suffice for calcium homeostasis. Cervical thymectomy is typically performed with operations for secondary disease, because the inferior glands and many parathyroid rests are near to or within the thymus.

Operations for tertiary hyperparathyroidism are guided by the intraoperative findings, which is most often multiglandular disease leading to either total parathyroidectomy with autotransplant or subtotal parathyroidectomy.

The most serious complication of parathyroidectomy, recurrent laryngeal nerve injury, is extremely rare. Persistent hypercalcemia because of failure to identify the adenoma or all hyperplastic glands, and permanent hypoparathyroidism can occur in 1% to 5% of patients. Transient, early postoperative hypoparathyroidism sometimes occurs because of chronic preoperative suppression of the remaining normal parathyroid tissue by the hyperfunctioning gland(s). Patients with established bone disease appear to be at an increased risk for early hypoparathyroidism. Permanent hypoparathyroidism is rare with the occurrence of <1%. Phosphorus as well as calcium should be measured postoperatively, because a successful operation typically corrects hypophosphatemia. In the "hungry bone" syndrome, phosphorus is taken up by the bone with calcium, and serum phosphorus will remain low. Such patients require supplemental calcium postoperatively until the syndrome resolves.

In the event of persistent or recurrent hypercalcemia, repeat laboratory testing is done first to confirm the diagnosis of hyperparathyroidism. Radionuclide and anatomic imaging studies are then repeated. When conventional imaging is negative, some institutions utilize transfemoral selective venous sampling for PTH in the neck and mediastinum, which may localize the side of the disease. Most persistent abnormal tissue is

found in the neck. Cervical reoperation carries substantially greater risks of recurrent nerve injury and permanent hypoparathyroidism. Mediastinal abnormal parathyroid glands can usually be removed thoracoscopically or via an open approach.

ADRENAL GLANDS

ANATOMY

The adrenal glands are small (3 to 5 g each), yellow, triangular glands located behind the peritoneum of the posterior abdominal wall, closely associated with the upper poles of the kidneys (Figure 19-9). The right adrenal gland lies posterior to the liver, and posterior and lateral to the inferior vena cava. The left adrenal is lateral to the aorta and just behind the superior border of the pancreatic tail.

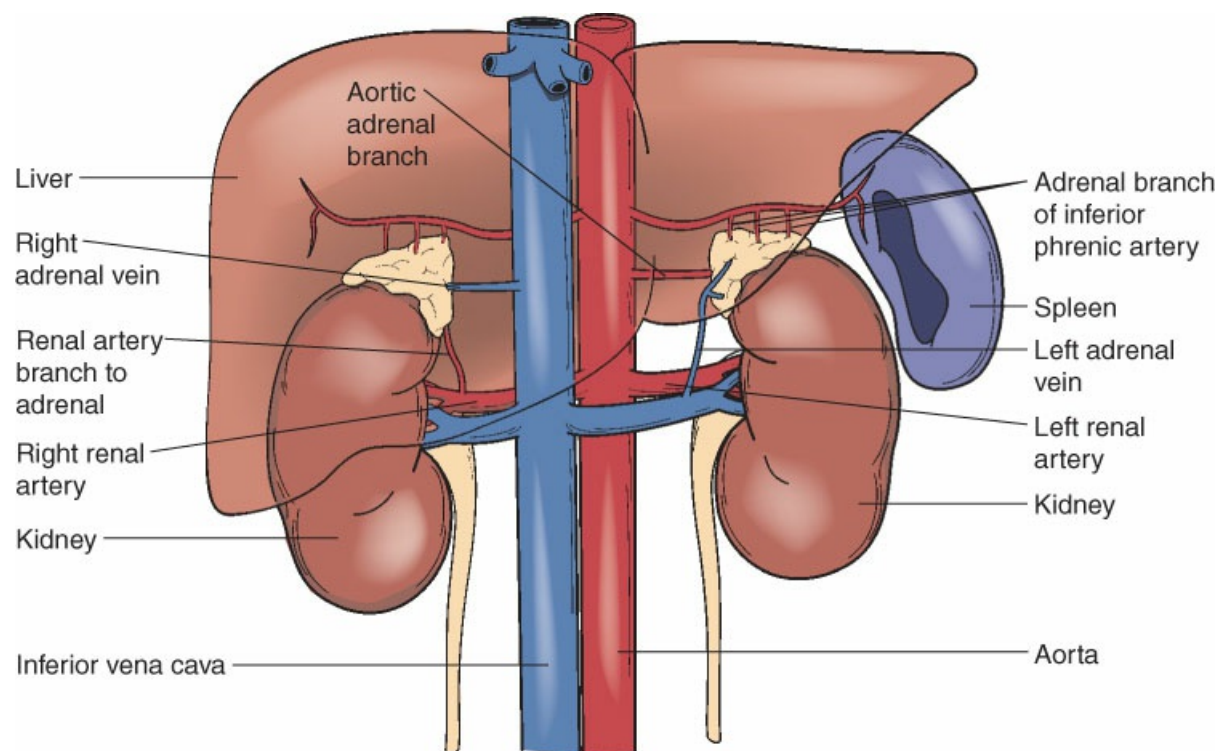

Figure 19-9 Anatomy of the adrenal glands showing their relations to the adjacent structure and their blood supply.

The arterial blood supply to the adrenal glands is from three main arteries: the superior adrenal artery branches from the inferior phrenic artery, the middle adrenal artery arises from the aorta, and the inferior adrenal artery is a branch from the renal artery. The adrenal veins are remarkably consistent in their location and drainage, but different by side. The right adrenal vein drains directly into the inferior vena cava, whereas the left adrenal vein drains into the left renal vein.

The adrenal gland is divided into two primary areas on the basis of embryologic development of the tissue types: the cortex, which is derived from the mesoderm; and the medulla, which arises from neural crest cells. The medulla is the only endocrine organ gland whose activity is controlled entirely by nervous impulses. The innervation of the adrenal medulla is unusual in that there are no postganglionic cells.

PHYSIOLOGY: ADRENAL CORTEX

The adrenal cortex has three layers, the outer zona glomerulosa, the middle zona fasciculata, and the inner zona reticularis. Each zone produces its own distinct hormones derived from cholesterol, which is converted to pregnenolone. The latter serves as the precursor for the glucocorticoids, mineralocorticoids, and androgenic steroids produced by the cortical cells (Table 19-5).

TABLE 19-5 Correlation of Adrenal Zones with Disease Syndromes and Abnormal Adrenal Function

Adrenal Zone	Hormone Produced	Normal Function	Hypersecretory Syndrome	Symptoms	Pearls		
Zona glomerulosa	Aldosterone	Electrolyte metabolism	Conn's syndrome	Hypokalemia	Insuppressible hyperaldosteronism and suppressed plasma renin		
				Hypertension			
				Muscle weakness			
Zona fasciculata	Cortisone	Protein and carbohydrate metabolism	Cushing's syndrome or disease	Buffalo hump	Exclude exogenous intake of glucocorticoids		
				Hydrocortisone		Violaceous striae	
						Moon facies	
						Truncal obesity	
						Hypertension	
Zona reticularis	Progesterone	Sexual differentiation	Adrenogenital syndrome	Virilism/feminization	Presents in early childhood		
	Androgen			Hyponatremia			
	Estrogen			Hypertension			
Medulla	Epinephrine	Sympathetic response	Pheochromocytoma	Episodic hypertension	10% are:		
					Malignant		
					Bilateral		
					Familial		
					Extra-adrenal		
	Norepinephrine			Headache			
				Sweating			
				Palpitations			

The zona glomerulosa produces and secretes mineralocorticoids, of which the most predominant is aldosterone. Secretion of aldosterone is primarily regulated by the renin–angiotensin system in a negative

feedback fashion, and is also influenced by plasma potassium concentration. In response to a decrease in renal blood flow, the juxtaglomerular cells within the kidney produce renin, which cleaves angiotensinogen into angiotensin I, which is then converted by angiotensin-converting enzyme in the lung to angiotensin II. Angiotensin II directly stimulates aldosterone release from the zona glomerulosa, which increases the exchange of sodium for potassium and hydrogen ions in the distal nephron. Aldosterone stimulates renal sodium reabsorption while promoting potassium wasting to modulate the body's electrolyte composition, fluid volume, and blood pressure.

The cells within the zona fasciculata secrete the glucocorticoid cortisol, stimulated by circulating adrenocorticotrophic hormone (ACTH) from the anterior pituitary and suppressed by cortisol feedback inhibition. Cortisol is involved in the intermediate metabolism of carbohydrates, proteins, and lipids. It increases blood glucose levels by decreasing insulin uptake and stimulating hepatic gluconeogenesis. Cortisol also slows amino acid uptake and peripheral protein synthesis while increasing peripheral lipolysis. Prolonged effects of high levels of cortisol include the induction of a catabolic state, proximal muscle wasting, truncal obesity, insulin-resistant diabetes, impaired wound healing, and immunosuppression.

The cells of the zona reticularis respond to ACTH by converting pregnenolone to 17-hydroxypregnenolone, which is then converted to dehydroepiandrosterone (DHEA), the major sex steroid produced by the adrenal glands. DHEA is converted by local tissues into testosterone. Adrenal production of sex hormones is responsible, in part, for the development of male secondary sexual features. Abnormal production can cause virilization in women.

DISEASE STATES

Hyperadrenocorticism and Hypercortisolism (Cushing's Syndrome and Cushing's Disease)

Cushing's syndrome (CS) refers to the signs and symptoms of hypercortisolism, whereas Cushing's disease (CD) is hypercortisolism caused by an ACTH-producing pituitary adenoma. CS is classified as either ACTH dependent or ACTH independent. ACTH-independent hypercortisolism most commonly results from exogenous corticosteroid administration but can also be caused by adrenocortical tumors including adenomas in 10% to 25% of patients with CS, adrenal cortical carcinomas (ACCs) in 8% of patients with CS, and bilateral adrenal hyperplasia in 1% of patients with CS. ACTH-dependent CS can be caused by excessive ACTH production secondary to the hypothalamus, releasing excessive amounts of corticotrophin-releasing hormone, pituitary adenomas (CD), which produce excessive amounts of ACTH, or extrapituitary ACTH-producing tumors such as bronchial carcinoids and small-cell lung cancer in 5% to 10% of cases. CD produces bilateral adrenal cortical hyperplasia and is responsible for approximately 70% of cases of endogenous CS.

Clinical Presentation of Cushing's Syndrome

CS usually presents in the third and the fourth decades, and it has a 4:1 female-to-male preponderance. Some of the classic clinical features include truncal obesity (90%), hypertension (80%), diabetes (80%), weakness (80%), purple striae (70%), hirsutism (70%), moon facies (60%), and lipodystrophy of the dorsocervical fat pad, which is described as a "buffalo hump." A number of other symptoms can be seen, including depression, mental changes, osteoporosis, kidney stones, polyuria, fungal skin infections, poor wound healing, menstrual

disturbances, and acne. However, patients may present with subclinical disease. In patients with CS, the diurnal variation in glucocorticoid secretion (high levels in the morning, declining during the day, with lowest levels in the evening) and the ability of the adrenal gland to increase cortisol secretion in response to ACTH stimulation are either lost or blunted. When CS is caused by ectopic ACTH and pituitary tumors, melanotropins are also secreted, leading to increased skin pigmentation.

Diagnosis of Cushing's Syndrome

In patients with suspected CS, a complete H&P examination looking for the above-mentioned symptoms is critical. It is particularly important to rule out sources of exogenous glucocorticoid exposure and to be aware of medications that might interfere with some screening tests. There are three main screening tests: urinary-free cortisol (at least two measurements), late-night salivary cortisol (two measurements), and low dose 1-mg overnight dexamethasone suppression test (DST). One of these tests should be performed, and if there is any abnormal result, with serial testing, one or two of the other tests should also be performed. A 24-hour urinary excretion of free cortisol $>300\text{ }\mu\text{g}$ is diagnostic for CS, 45 to $300\text{ }\mu\text{g}$ is indeterminate, and $<45\text{ }\mu\text{g}$ is normal, although 10% to 15% of patients with CS will have a normal test on serial sampling.

If CS is confirmed by one of the above-mentioned tests, a workup is performed to determine the subtype of CS affecting the patient. Plasma ACTH measurement segregates patients into ACTH-dependent or ACTH-independent subtypes. In patients with a suppressed ACTH level ($<5\text{ pg/mL}$), the CS etiology is caused by a primary adrenal tumor. CT scan or magnetic resonance imaging (MRI) of the abdomen should be performed to localize the mass.

If the ACTH level is normal or increased, then the patient should have a pituitary MRI to evaluate for a pituitary tumor.

Treatment: Cushing's Disease

CD can temporarily be controlled with the use of agents that inhibit steroid biosynthesis, such as metyrapone, ketoconazole, mifepristone, or aminoglutethimide. Nearly all patients will eventually develop a tolerance to these medications and, therefore, this approach is generally reserved for patients who are poor surgical candidates.

Primary Adrenal Cushing's Syndrome

Adrenal Adenoma

Solitary, unilateral, benign adenomas are the cause of primary adrenal hypercortisolism in 80% to 90% of patients. The treatment of choice is laparoscopic unilateral adrenalectomy. All of these patients should receive perioperative doses of steroids. Biochemical evaluation of adrenal function should be performed postoperatively to determine if exogenous supplementation is necessary until the remaining adrenal tissue regains function.

Bilateral Adenomas

Patients with bilateral cortisol-secreting adenomas are ideally treated with bilateral cortical-sparing laparoscopic adrenalectomy.

Primary Aldosteronism

Primary aldosteronism (PA) (Conn's syndrome) is defined as inappropriate hypersecretion of aldosterone in the absence of activation of the renin–angiotensin system. The syndrome is twice as common in women as in men, and most commonly occurs between the fourth and the sixth decades of life. Patients with PA produce excess aldosterone that is not responsive to the renin–angiotensin axis and that is not suppressed by salt loading. PA has been reported in >10% of hypertensive patients, 20% of patients with resistant hypertension. Although the classic presentation of PA is hypertension and hypokalemia, only 30% of patients will have hypokalemia on presentation. The importance of diagnosing PA is that it may be surgically curable, and these patients have higher cardiovascular morbidity and mortality than matched patients with a hypertension of other etiologies.

Clinical Presentation

The vast majority of patients will present without clinical symptoms, but will often have a history of poorly controlled hypertension. Excess aldosterone increases total-body sodium, decreases potassium levels, and increases extracellular volume, resulting in metabolic alkalosis and hypertension. The classic biochemical findings include persistently elevated plasma and urinary aldosterone levels and reduced plasma renin activity unresponsive to stimulation. Aldosterone is normally secreted in response to a reduced effective blood volume and renal blood flow, sodium depletion or restriction, and potassium loading. It stimulates absorption of sodium at the distal convoluted and cortical collecting tubules. Sodium is reabsorbed at the expense of hydrogen and potassium ions.

Diagnosis

The diagnosis is suspected in patients with moderate or severe hypertension or drug-resistant hypertension, hypertension and hypokalemia, hypertension and an adrenal lesion, or hypertension in a patient with a family history of PA, early-onset hypertension, or the sequelae of hypertension. Fifty-five to sixty percent of these patients have an adrenal adenoma, whereas 35% to 45% have bilateral hyperplasia. Rarely, an adrenal cortical adenoma can be a part of MEN1 syndrome.

An aldosterone-to-renin ratio (ARR) is the best initial screening test. Prior to testing, hypokalemia should be corrected and sodium intake should not be restricted; certain medications like spironolactone, potassium-wasting diuretics, and chewing tobacco should be stopped 4 weeks prior to testing. An ARR >20 is suggestive of PA and an ARR >30 is definitive for a diagnosis of PA. If a patient has a positive ARR, confirmation with oral sodium loading, saline infusion, fludrocortisone suppression, or captopril challenge tests can be used. Once PA has been confirmed, all patients should have a CT scan of the abdomen. Adrenal vein sampling for aldosterone levels in the bilateral adrenal veins is used to confirm that a lesion found on cross-sectional imaging is the source of hypersecretion.

Treatment

Patients with unilateral aldosteronomas should have their hypertension and hypokalemia normalized prior to surgical intervention, often with a mineralocorticoid receptor antagonist (like spironolactone). Laparoscopic unilateral adrenalectomy is the treatment of choice in these patients. When adenomas are removed, the blood

pressure becomes normal in 70% of cases; the remainder will require modest antihypertensive therapy. Patients with hyperaldosteronism that cannot be localized to one adrenal gland are managed with spironolactone and symptomatic treatment. In most of these patients, bilateral adrenal hyperplasia (diffuse disease) is the cause of the hyperaldosteronism, and bilateral adrenalectomy is not recommended.

Adrenal Cortical Carcinoma

ACCs are rare tumors with a worldwide incidence of 2 per million people annually. Although they can occur at any age, they demonstrate a peak and are most commonly diagnosed in the fourth and fifth decades. They are usually unilateral, and symptoms are most often related to hormone hypersecretion found in 40% to 60% of cases. The prognosis is generally poor, with 50% to 70% of patients presenting with metastatic disease. Poor prognosis is related to advanced stage and incomplete surgical resection, and there is debate about the prognostic significance of tumor grade, hormonal hypersecretion, age, gender, and tumor size.

Most ACCs are large, often >6 cm, encapsulated, friable, and have extensive central necrosis and hemorrhage. It is often difficult to differentiate large benign adrenal neoplasms from malignant lesions purely on the basis of cellular characteristics. Venous or capsular invasion and distant metastases are the most reliable signs of malignancy. However, tumor necrosis, intratumoral hemorrhage, marked nuclear and cellular pleomorphism, and the presence of many mitotic figures per high-power field all strongly support the diagnosis of ACC.

Clinical Presentation

Over 50% of patients with ACCs present with CS; 15% present with virilizing, feminizing, and purely aldosterone-secreting carcinomas; and 10% of tumors are found to be hormonally active only by biochemical studies. However, in the majority of cases, ACCs present as an incidental finding on imaging. An abdominal mass is a common finding. Women with virilizing tumors will have hirsutism, temporal balding, increased muscle mass, and amenorrhea. Boys will present with precocious puberty. Men with virilizing tumors will typically present with gynecomastia, testicular atrophy, impotence, or decreased libido.

Diagnosis

CT scan is the imaging modality of choice for adrenal lesions. Features on abdominal CT that suggest that an adrenal mass is a carcinoma include large size, irregular borders, heterogeneity, evidence of central necrosis, stippled calcifications, regional adenopathy, invasion of adjacent structures, and the presence of metastases. ACCs have a predilection for extension through the adrenal vein.

Treatment

The treatment of choice is surgical excision with total gross tumor removal. Resection is possible in 80% of cases. If patients present with early disease, adrenalectomy and excision of involved regional lymph nodes may be all that is necessary. If there is a presence of local invasion or visceral metastases, ipsilateral nephrectomy and resection of contiguous structures or hepatic metastases are indicated. When ACC is suspected preoperatively, an open adrenalectomy is the recommended surgical approach because recurrence rates and long-term survival related to oncologic resection are improved when compared with a laparoscopic approach.

The overall prognosis of ACC is poor. Unadjusted 5-year observed survival is 30% and ranges from 24%

to 44%, with worse survival in older patients. Patients with negative resection margins have a median survival of 51 months compared with 7 months in patients who had positive resection margins. Survival has been relatively unchanged for the past 30 years.

Incidentally Discovered Adrenal Mass

With the increasing use of CT, MRI, and ultrasound, incidentally discovered adrenal masses have become the most common presentation. These so-called adrenal “incidentalomas” are typically asymptomatic, and therefore present a unique challenge for the managing physician. The prevalence of an adrenal incidentaloma has been estimated at 0.6% to 5% when upper abdominal CT scans are evaluated. Incidental adrenal lesions are noted on 8.7% of patients on autopsy.

For all incidentalomas >1 cm in size, it is essential to assess for functionality with clinical and laboratory evaluation regardless of the presence or absence of symptoms because some patients may present with subclinical disease. The diagnostic approach to the adrenal incidentaloma should consist of clinical, laboratory, and imaging evaluation to assess for hypercortisolism, aldosteronism, PHEO, or a malignant adrenal lesion.

Approximately 80% of incidentally discovered adrenal masses are nonfunctioning adenomas, 5% are subclinical cortisol-secreting CS, 5% are PHEO, 1% are aldosteronoma, <5% are adrenocortical carcinomas, and 2.5% are metastases to the adrenal gland.

Diagnosis

To assess for CS, the 1-mg overnight DST is a good initial screening test to evaluate for excess cortisol (subclinical CS). PHEO should be assessed with serum metanephrines and follow-up 24-hour urine catecholamines when results are equivocal. Hyperaldosteronism should be assessed with serum ARR (see Pheochromocytoma and Aldosteronoma sections).

The next step is to determine if the lesion has radiographic findings concerning for malignancy. If the lesion is <4 cm with heterogeneous, regular borders, the patient should be tested for a hormonally active tumor. If there is no evidence of an aberrant hormonal milieu, the patient should be followed. If there is evidence of a hormonally active tumor, the patient should undergo adrenalectomy. If the CT scan shows a lesion that is ≥ 4 cm and has features that are indeterminate or consistent with malignancy, a hormonal workup should be completed and the tumor surgically removed as is appropriate on the basis of the suspected etiology.

Finally, if the lesion does not meet any of the above-mentioned criteria and occurs in a patient with a history of cancer, a metastatic lesion should be considered. It is very rare that the diagnostic workup necessitates an adrenal biopsy; however, if a biopsy is indicated, the practitioner must be sure that the lesion is not a PHEO.

Treatment

If there is no evidence of an adrenal tumor requiring surgical excision, patients should have a follow-up radiographic test in 6 to 12 months and then annually for 1 to 2 years with evaluation for hormonal disturbances at the time of diagnosis and then each year for 3 years.

All PHEOs should be resected after appropriate preoperative treatment (see Pheochromocytoma section).

In patients with PA with venous sampling showing a unilateral source of aldosterone, laparoscopic total adrenalectomy is indicated. Patients with hyperaldosteronism that is bilateral, or in patients who are not surgical candidates, can be managed with mineralocorticoid receptor blockers. Any tumor with concerning findings on CT, and most lesions >4 cm, should be resected because of the risk for adrenal cancer. In cases of isolated adrenal metastasis, resection may be warranted depending on the underlying primary malignancy.

Medulla: Pheochromocytoma

PHEOs are tumors arising from catecholamine-producing chromaffin cells in the adrenal medulla. Most are hormonally active, producing norepinephrine (NE) and epinephrine (EPI). Few produce EPI only, which can be seen in heritable causes such as MEN2. Vasoconstriction occurs from alpha-adrenergic stimulation and increased cardiac output occurs from beta-adrenergic stimulation, all resulting in hypertension. The incidence of PHEOs among hypertensive patients is 0.1% to 2%. Extra-adrenal lesions are classified as “paragangliomas.” These extra-adrenal sites may be anywhere from the base of the skull to the pelvis, but are most often para-aortic.

Ninety-eight percent of PHEOs are located in the abdominal cavity. In order to convert NE to EPI, phenylethanolamine-*N*-methyltransferase must be induced. Extra-adrenal tumors do not have this activated enzyme and thus usually secrete only NE. Plasma normetanephrine levels are elevated in 97% of patients with adrenal PHEO and 100% of patients with extra-adrenal PHEOs.

Clinical Presentation

Although patients with PHEOs may have extremely variable presentations, most have episodic hypertension associated with palpitations, headache, and sweating. These symptoms are a direct result of sustained or paroxysmal secretion of NE and/or EPI. Patients may also experience a sense of impending doom, significant anxiety, weight loss, and constipation. Physical signs of an attack may include pallor, flushing, and sweating. Most attacks are short-lived, lasting 15 minutes or less, and can be precipitated by trauma including invasive medical procedures, physical activity, exertion, changes in position, alcohol intake, micturition, smoking, or labor. Hypertension can be episodic, sustained or widely fluctuating, and superimposed on sustained hypertension. Fifty percent of these patients have sustained hypertension; however, some patients exhibit only mild clinical symptoms, making the diagnosis difficult. PHEO typically most commonly presents as a sporadic tumor, but may also be found as a part of the MEN syndromes 2A and 2B. PHEOs are also associated with many familial disorders, including von Recklinghausen’s disease, von Hippel-Lindau, Sturge-Weber syndrome, and succinate dehydrogenase deficiencies.

Diagnosis

Evaluating patients for PHEO or functional paraganglioma includes plasma-free metanephrine and normetanephrine with confirmatory 24-hour urine catecholamines and metanephrines, and chest and abdominal CT or MRI. All patients diagnosed with a PHEO should undergo genetic counseling. If there is a suspicion of multiple tumors or if CT is negative, DOTATATE Gallium-68 PET scan is indicated, which is more sensitive and specific than metaiodobenzylguanidine (MIBG) scan/octreoscan.

Treatment

Once the diagnosis of PHEO is confirmed, patients should be started on alpha-blockade (phenoxybenzamine or doxazosin). Doses of phenoxybenzamine should be increased until adequate alpha-blockade is achieved. During this period, the patient must be kept adequately hydrated to maintain adequate intravascular volume. After the patient is alpha blocked, beta-blockade is used 10 days prior to surgery or if the patient is tachycardic. It is critical to initiate beta-blocker therapy only after adequate alpha-blockade has been achieved. Patients with PHEO have severe peripheral vasoconstriction, increased systemic vascular resistance, and increased cardiac afterload. In order to maintain perfusion, patients compensate by increasing heart rate and stroke volume.

If the PHEO is resectable, laparoscopic adrenalectomy is the procedure of choice. Patients must have long-term follow-up after resection because 10% to 15% of patients with PHEO will recur.

Treatment of Complications

The morbidity and complications associated with adrenalectomy are typically a consequence of the underlying adrenal pathology. For example, among patients who are undergoing adrenalectomy for CS, the increased susceptibility to infection, deep venous thrombosis, poor wound healing, and mild glucose intolerance are primarily consequences of hypercortisolism.

Intraoperative complications include hypertension and hemorrhage secondary to inadvertent injury to the adrenal vein, especially during right adrenalectomy. The surgeon should secure control of the venous drainage of the adrenal gland and divide the adrenal vein before manipulating any tumors. The risk of significant changes in blood pressure during adrenalectomy for PHEO is minimized with adequate preoperative preparation that includes volume replacement and adrenergic blockade. Intraoperative hypertension, usually associated with manipulation of the PHEO, is managed with nitroprusside.

Perhaps the most important postoperative complication of adrenalectomy is the onset of occult adrenal insufficiency or Addisonian crisis as a result of inadequate glucocorticoid (cortisol) replacement. Patients who undergo unilateral adrenalectomy for an adrenal cause of CS are treated with hydrocortisone perioperatively because the contralateral adrenal gland is assumed to be suppressed until proven otherwise. Patients who undergo unilateral adrenalectomy for PA, PHEO, or a nonfunctional adrenal tumor (e.g., adrenal cyst, myelolipoma) do not need cortisol replacement.

Another important cause of adrenal insufficiency is long-term corticosteroid therapy ACTH and adrenal suppression are a result of such treatment, when it has been longer than a week. These patients cannot respond normally to the stress of surgery by increasing their secretion of cortisol and become relatively adrenal insufficient in the perioperative period, unless adequate replacement is given.

Postural hypotension or dizziness, nausea, vomiting, abdominal pain, weakness, fatigability, hyperkalemia, and hyponatremia and fever are common symptoms and signs of adrenal insufficiency. When adrenal insufficiency is suspected in an unstable patient, it is appropriate to draw blood to measure cortisol and then immediately to give the patient parenteral steroids (100 mg hydrocortisone intravenously).

The standard method is to establish that the patient has adequate adrenal reserve (i.e., demonstrate the ability of the remaining adrenal gland to respond appropriately to ACTH). This can be done with an ACTH stimulation test, which involves administering 250 mg synthetic ACTH by intravenous bolus or intramuscular injection after a baseline plasma cortisol level is drawn. Plasma cortisol is then measured at 30 and 60 minutes.

The test should be performed before 9:00 AM, and only if there are no known contraindications. If the baseline cortisol level is 20 mg/dL or greater and increases >7 mg/dL, then the hypothalamic–pituitary–adrenal (HPA) axis is normal. If the cortisol level is <20 mg/dL and increases <7 mg/dL, then the HPA axis is abnormal. Until the HPA axis is normal, the patient needs maintenance hydrocortisone.

MULTIPLE ENDOCRINE NEOPLASIA SYNDROMES

The hereditary syndromes of the endocrine and neuroendocrine glands are collectively referred to as MEN syndromes and encompass MEN1, MEN2—including 2A and 2B—and MEN4. These syndromes are a group of heritable tumors that may be benign or malignant. MEN1, also known as Wermer Syndrome, is associated with PHP, duodenopancreatic neuroendocrine tumors (NETs), and pituitary tumors, and is caused by a germline mutation in the MEN1 gene. The MEN2 syndromes include MTC, PHEO, and parathyroid adenomas or hyperplasia. MEN2 is caused by germline mutations in the RET gene. MEN2 is further divided into type 2A, type 2B, or familial medullary thyroid carcinoma (FMTC).

MULTIPLE ENDOCRINE NEOPLASIA SYNDROME TYPE 1

MEN1 is a mutation in the MEN1 gene inherited in an autosomal dominant fashion, with an estimated prevalence of 1 in 30,000 people. The MEN1 gene is located on chromosome 11q13 and encodes the protein menin. Over 1,300 pathogenic variants have been identified in the MEN1 gene to date. The manifestations of MEN1 have variable penetrance and include the following: PHP, duodenopancreatic NET, and pituitary tumors. Clinical features are used to diagnose MEN1 with two of the three manifestations. Familial MEN1 is defined as at least one of the features with one first-degree relative that has one or more of these tumors, or two first-degree relatives with a known germline mutation. Patients typically present with initial symptoms between 20 and 30 years of age. The age-related penetrance of MEN1 is 45% to 73% by age 30, 82% by age 50, and 96% by age 70.

Primary Hyperparathyroidism

The most common manifestation and frequently the first presenting sign of MEN1 is PHP with parathyroid tumors. PHP occurs in 80% to 100% of MEN1 patients by the age of 50. Unlike sporadic PHP, which typically presents as a solitary parathyroid adenoma in the fifth or sixth decade of life, MEN1 patients have multigland parathyroid hyperplasia and present in the third decade of life. In individuals with an apparently sporadic PHP, of MEN1 is <5%, but the prevalence is higher in individuals diagnosed with these tumors before age 30. Parathyroid carcinoma is rare in MEN1. Patients, especially those with a known family history, may present with incidental hypercalcemia and elevated PTH levels. Symptoms may include neurocognitive dysfunction with fatigue, lethargy, depression, sleep disturbance; renal dysfunction with nephrolithiasis; gastrointestinal dysfunction with constipation, nausea, bloating, abdominal pain; and skeletal effects of increased bone resorption with decreased bone mineral density or fragility fracture. Surgery for PHP in MEN1 patients should include exploration of all parathyroid glands, subtotal (3 to 3.5 gland removal) parathyroidectomy or total parathyroidectomy with a reimplantation of parathyroid in the sternocleidomastoid or brachialis muscle. Although total parathyroidectomy with reimplantation has lower recurrence rates, it has

the added risk of permanent hypoparathyroidism rendering necessity for multiple daily doses of calcium and calcitriol to maintain eucalcemia. Additionally, cervical thymectomy should be performed during the index operation to mitigate the risk of recurrent PHP and thymic carcinoid in the future. Recurrence rates for PHP in MEN1 are high and patients may require remedial parathyroidectomy.

Duodenopancreatic Neuroendocrine Tumors

Duodenopancreatic NETs are the second most common endocrine manifestation in MEN1, occurring in up to 80% of patients by age 40 years. These tumors may be nonfunctional or hypersecreting with gastrinoma, insulinoma, vasoactive intestinal peptide tumor (VIPoma), glucagonoma, or somatostatinoma (Table 19-6). Gastrinomas are the most common functional NETs in MEN1 and account for the majority of morbidity and mortality. Typically, these tumors are small and multifocal and are located throughout the duodenum in the so-called “gastrinoma triangle.” These gastrinomas cause Zollinger-Ellison syndrome (ZES) of peptic ulcer disease and up to half are malignant. Although ZES may be sporadic, approximately one-third of patients with ZES will carry an MEN1 mutation. Nonfunctional NETs are increasing in prevalence with the accuracy of high-resolution CT and MRI as well as endoscopic ultrasonography for surveillance in individuals known to have MEN1, with a frequency as high as 55% by age 40. These nonfunctional tumors may be malignant and metastases are correlated with tumor size, with tumors >2 cm having higher rates of metastases and disease-specific mortality. Glucagonomas, VIPomas, and somatostatinomas are rare but have higher rates of malignancy than other NETs. Insulinomas are typically benign but have higher rates of metastases for MEN1 patients than sporadic tumors. Although they can be located throughout the pancreas, insulinomas are common in the tail. Selective arterial calcium stimulation can help determine the location of insulinoma in patients with multiple NETs.

TABLE 19-6 Multiple Endocrine Neoplasia Type 1 Duodenopancreatic Neuroendocrine Tumors: Penetrance and Clinical Features

Tumor Type	Estimated Penetrance (%)	Symptoms
Gastrinoma	≤70	Peptic ulcer disease Diarrhea Abdominal pain Weight loss
Nonfunctioning	20–55	Symptoms from local compression or obstruction
Insulinoma	10	Whipple's triad: fasting symptomatic hypoglycemia, relieved by glucose
Vasoactive intestinal peptide	1	Watery diarrhea Hypokalemia Achlorhydria
Glucagonoma	1	Diabetes mellitus Diarrhea Depression Necrolytic migratory erythema Thromboembolic disease

Somatostatinoma	<1	Diabetes mellitus Diarrhea Cholestasis Hypochlorhydria Weight loss
------------------------	--------------	---

The timing and extent of surgery for NET depends on the symptoms of hormonal secretion as well as size, extent, and location of disease. Preoperative evaluation with cross-sectional imaging CT or MRI as well as Gallium Ga 68-DOTATATE positron emission tomography (NET PET) may be used to localize tumors. NET PET is more sensitive and specific than octreotide nuclear imaging. Intraoperative ultrasound may also be used to identify small tumors. NETs may be amenable to enucleation or may require distal or subtotal pancreatectomy or pancreaticoduodenectomy (Whipple procedure), and in some cases, total pancreatectomy. Surgery is typically recommended for hormonally active tumors or size >2 cm. The goals of surgery are to alleviate symptoms of hormonal secretion and lower the risk of distant metastases and disease-specific mortality. Laparoscopy, when appropriate for the tumor size and location, may be safely employed. Medical management includes long-acting somatostatin analogs that can suppress hormonal activity.

Pituitary Tumors

Approximately 15% to 50% of MEN1 patients will develop a pituitary tumor. Two-thirds are microadenomas (<1.0 cm in diameter), and the majority of these tumors are prolactin-secreting with an estimated penetrance of 20%. Prolactinomas may cause symptoms of galactorrhea, amenorrhea/dysmenorrhea, or hypogonadism. Other pituitary tumors can include somatotropinomas and corticotropinomas, or they may be nonfunctioning.

Medical therapy to suppress hypersecretion is the first line of therapy for MEN1-associated pituitary tumors. Surgery is often necessary for patients who are resistant to this treatment or who develop macroadenomas or symptoms of compression. Radiation therapy may be used for patients with incomplete surgical resection.

Other MEN1-Associated Tumors

Manifestations of MEN1 may also include carcinoid tumors primarily of the foregut, bronchi, thymus, or gastric, and these can be found in 5% to 10% of MEN1 patients. Skin and soft-tissue lesions are also common findings including lipomas in 30% and facial angiofibromas or collagenomas in 75% to 80%. Adrenal lesions may be found in up to 50% of MEN1 patients including benign cortical adenomas, nodular hyperplasia, or adrenocortical carcinoma. Thyroid adenomas, thyroid carcinoma, and PHEO are found less frequently, but have also been associated with MEN1.

Making the Diagnosis of MEN1

The diagnosis of MEN1 may be challenging in the absence of a significant family history because of the unrelated presenting symptoms of MEN1-associated tumors which can lead to a delay in diagnosis upward of 10 years in many patients. Subsequent generations of MEN1 carriers in known familial cohorts are diagnosed at an earlier age, but still many nonindex family members already have MEN1 manifestations at the time of

diagnosis. Genetic counseling is recommended for the following: gastrinoma at any age, multifocal NET at any age, PHP before age 30, recurrent PHP, the presence of one major tumor manifestation of MEN1 and one other MEN1-associated tumors, two or more MEN1-associated tumors, PHP and a family history of PHP, pituitary adenoma, NET, or carcinoid. For individuals meeting diagnostic criteria, the rate of detecting an MEN1 gene mutation is 75% to 90%.

MULTIPLE ENDOCRINE NEOPLASIA SYNDROME TYPE 2

The MEN2 syndrome pathology includes MTC, PHEO, and PHP with parathyroid adenoma or hyperplasia. MEN2 is inherited in an autosomal dominant fashion with a defect in the RET proto-oncogene on chromosome 10q11.2 which encodes a tyrosine kinase receptor. The prevalence of MEN2 is estimated as 1 in 35,000 with the majority of cases subtype 2A. The MEN2 syndrome has subclassifications based on the additional clinical characteristics in the patient or the family cohort. MEN2A, or Sipple syndrome, includes MTC, PHEO, and/or PHP with additional features of cutaneous lichen amyloidosis, or Hirschsprung disease. Features of MEN2B are mucosal neuromas of the lips and tongue, thickening of corneal nerve fibers, distinctive facies with enlarged lips, Marfanoid body habitus, and MTC. An additional subtype of MEN2 is FMTC which includes a RET mutation and MTC but no family or personal history of PHEO or PHP.

Medullary Thyroid Carcinoma

MTC originates in parafollicular calcitonin-secreting cells (C cells) of the thyroid gland often in a background of C-cell hyperplasia (CCH). Elevations in plasma calcitonin levels are indicators of MTC or CCH. MTC represents up to 3% of thyroid carcinomas, of which about 75% are sporadic. Patients with MEN2-associated MTC present at an earlier age than the sporadic cases, which typically occur in the fifth or sixth decade of life. MEN2 should be suspected when MTC occurs at an early age, or is multifocal or bilateral. Up to 95% of patients with MEN2A will develop MTC.

The average survival rate for MTC is lower than that for more common thyroid cancers, with 83% 5-year survival for MTC compared with 90% to 94% 5-year survival for papillary and follicular thyroid cancer. Survival is correlated with stage at diagnosis, and reduced survival in MTC can be accounted for in part by a high proportion of late-stage diagnosis. Survival rates for MTC with disease confined to the thyroid gland approaches 96% at 10 years, and are the rationale for risk-reducing thyroidectomy in MEN2. MEN2 patients undergoing thyroidectomy for MTC should be screened for PHEO with plasma metanephrine and normetanephrine assays.

MTC is typically the first presentation of MEN2. In MEN2 familial cohorts, the biochemical manifestations of MTC with elevated calcitonin and/or nodular disease of the thyroid gland generally appear between the ages of 5 and 25 years. In patients who do not undergo screening and prophylactic thyroidectomy, MTC typically presents as a palpable neck mass by age 20 and more than half of these patients will have cervical lymph node metastases at the time of diagnosis. Patients with locally advanced bulky cervical disease or hepatic metastases may present with diarrhea, which is a poor prognostic indicator.

Risk-reducing thyroidectomy is the preferred treatment strategy for patients with MEN2. The timing of surgery depends on the risk classification based on specific RET codon mutation as well as periodic thyroid

ultrasound and calcitonin assay. Children with moderate risk mutations should have a PE, ultrasound of the neck, and measurement of the serum calcitonin beginning around age 5. Children with negative calcitonin may be followed at semiannual or annual intervals. The timing of surgery should be determined by a multidisciplinary group of pediatricians, endocrinologists, and surgeons in conjunction with the child's parents on the basis of the findings of screening evaluations. Total thyroidectomy with or without central neck lymph node dissection is indicated in these patients.

Genetic counseling for RET mutation testing is recommended for all patients with MTC, regardless of family history suggestive of MEN2.

Pheochromocytoma

PHEOs arise from the adrenal medulla catecholamine-producing chromaffin cells. These tumors should be suspected in patients with refractory hypertension, symptoms of episodic headache, palpitations, diaphoresis, or chest pain. Evaluation should include measurement of plasma metanephrine and normetanephrine, the metabolites of EPI and NE, which confirm the diagnosis if values are greater than five times the upper limit of normal. Indeterminate plasma results can be followed with 24-hour urinary testing for catecholamines as needed. PHEO can be localized with cross-sectional imaging by CT, MRI, iodine I 131-MIBG scintigraphy or positron emission tomography imaging. PHEO can be sporadic or associated with MEN2, which should be suspected in cases of bilateral or multifocal PHEO, age <35, or a personal or family history of MTC or PHP. MEN2-associated PHEOs are less likely to be malignant than those from sporadic disease. Other genetic disorders can predispose to PHEO, including neurofibromatosis type 1, von Hippel-Lindau disease, and succinate dehydrogenase mutations.

Laparoscopic adrenalectomy is the mainstay of treatment for PHEO. If disease at the time of presentation is unilateral, contralateral metachronous PHEO may develop in up to 75% of patients. However, unilateral adrenalectomy should be pursued in these patients with close follow-up because of the risks of adrenal insufficiency following bilateral adrenalectomy. Bilateral adrenalectomy should be performed as the initial operative strategy for patients with bilateral disease at presentation. Cortical-sparing adrenalectomy is employed by some surgeons to prevent adrenal insufficiency but has associated risks of PHEO recurrence. Adrenalectomy should be performed only after appropriate blockade of catecholamines with alpha-adrenergic receptor antagonists such as phenoxybenzamine or doxazosin. Additional hypertensive control with beta-blocking agents can be initiated only after alpha-blockade has commenced to avoid unopposed beta-blockade, which will worsen hypertension in these patients.

For known MEN2 patients, screening for PHEO should be considered by age 11 for high-risk mutations and age 16 for moderate risk with periodic plasma metanephrines. Imaging should be obtained to localize tumors in those who have elevated results.

Primary Hyperparathyroidism

PHP in MEN2 has less severe manifestations than in MEN1, often with only mild hypercalcemia. The pathology is more likely from solitary adenoma than multigland hyperplasia in MEN1, but patients still have higher rates of multigland disease (50%) than the sporadic population (85%). PHP is rarely the initial manifestation of MEN2. Most patients with MEN2-related PHP are incidentally diagnosed at the time of

thyroidectomy for MTC. Otherwise, surgical indications for MEN2-associated PHP are similar to those for sporadic disease. Because of the high rates of multigland hyperplasia, a four-gland exploration is recommended. Recurrence rates for PHP after parathyroidectomy are lower for MEN2 than for MEN1, but still higher than the sporadic population.

For known MEN2 patients, screening for PHP should be considered by age 11 for high-risk mutations and age 16 for moderate risk with periodic serum calcium and PTH assays.

Multiple Endocrine Neoplasia Syndrome Type 2B

The MEN2B subtype, mucosal neuroma or Wagenmann-Froboese syndrome, accounts for about 5% of MEN2 cases, and is characterized by oral mucosal neuromas, a Marfanoid body habitus, and early-onset aggressive MTC with complete penetrance. PHEOs occur in about 50% of MEN2B cases; about half are multiple and often bilateral. Symptomatic PHP is very uncommon in this cohort. Nearly half of MEN2B patients will also have diffuse ganglioneuromatosis of the gastrointestinal tract.

Genetic testing can classify individuals at the highest risk of MTC on the basis of the RET variant detected. Those with MEN2B and RET codon M918T are associated with the youngest age of MTC and highest disease mortality which can inform the timing of thyroidectomy. Total thyroidectomy should be considered by 1 year of age in the highest risk patients with M918T mutations. Children with other high-risk mutations may undergo prophylactic thyroidectomy at age 5 or earlier, on the basis of the serum calcitonin levels. A central neck dissection is typically performed only if there is radiographic evidence of metastatic lymph node involvement or if the serum calcitonin level is >40 pg/mL to lower the risk of permanent hypoparathyroidism.

SUGGESTED READINGS

- Bilezikian JP, Brandi ML, Eastell R, et al. Guidelines for the management of asymptomatic primary hyperparathyroidism: summary statement from the Fourth International Workshop. *J Clin Endocrinol Metab.* 2014;99:3561–3569.
- Eidman KE, Wetmore JB. The role of parathyroidectomy in the management of secondary hyperparathyroidism. *Curr Opin Nephrol Hypertens.* 2017;26(6):516–522.
- Haugen BR, Alexander EK, Bible KC, et al. 2015 American Thyroid Association Management Guidelines for Adult Patients with Thyroid Nodules and Differentiated Thyroid Cancer. The American Thyroid Association Guidelines Task Force on Thyroid Nodules and Differentiated Thyroid Cancer. *Thyroid.* 2016;26:1–133.
- Wilhelm SM, Wang TS, Ruan DT, et al. The American Association of Endocrine Surgeons Guidelines for Definitive Management of Primary Hyperparathyroidism. *JAMA Surg.* 2016;151:959–968.

Sample Questions

Questions

Choose the best answer for each question.

1. A 20-year-old woman is seen in clinic because of a thyroid nodule. She is asymptomatic and her past medical history is unremarkable. She takes no medications. There is a 1-cm firm, solitary, nodule in the lateral aspect of the left lobe of the thyroid. A radionuclide scan showed no uptake of tracer in the nodule. Ultrasonography shows a solid, homogeneous 1-cm mass. FNA cytology shows a follicular neoplasm. What is the next best step in management?
 - A. Irradiation (radioactive iodine)
 - B. Thyroid suppression with thyroxine
 - C. Incisional biopsy and enucleation if benign
 - D. Total thyroidectomy
 - E. Left thyroid lobectomy

2. A 50-year-old woman is seen in clinic because of weight loss, restlessness, and palpitations. She also has noted leg swelling and excessive hair loss. Her past medical history is unremarkable. She takes no medications. She is afebrile. On examination, she is tachycardic and has a fine tremor. She has mild exophthalmos. Her thyroid is smooth and uniformly enlarged. TSH levels are low, and T3 and T4 levels are elevated. What is the next best step in management?
 - A. Radioactive iodine
 - B. Early operation
 - C. Propranolol
 - D. Antithyroid medication
 - E. Thyroxine suppression

3. Which of the following statements is true?
 - A. Papillary carcinoma is the most common and the most aggressive form of thyroid cancer.
 - B. FNA biopsy can be diagnostic for follicular carcinoma.
 - C. Anaplastic carcinoma is the least common and the most aggressive form of thyroid cancer.
 - D. Follicular thyroid carcinoma may be associated with flushing and diarrhea.
 - E. Thyroglobulin is a commonly used tumor marker in the assessment of thyroid cancer.

4. A 55-year-old male with a history of end-stage renal disease is successfully managed medically for secondary hyperparathyroidism. He subsequently undergoes a renal transplant and is taken off his cinacalcet. He shows a moderate decrease in his PTH; however, it is still elevated to 250 pg/mL (normal 10 to 65) and his calcium increases to 11.2 mg/dL (normal 8.5 to 10.5). Creatinine level is higher than his new baseline at 1.7 mg/dL (normal 0.6 to 1.2). His sestamibi does not show clear uptake, but his ultrasound shows two vague hypoechoic soft-tissue masses near the thyroid that are typical for enlarged parathyroids. What is the best treatment plan for this patient?
 - A. Resume cinacalcet
 - B. Observation
 - C. Four-gland parathyroid exploration with subtotal parathyroidectomy/thymectomy
 - D. Focal parathyroidectomy with ioPTH monitoring
 - E. Resume dialysis to protect his renal transplant

5. A 40-year-old healthy woman is found to have a serum calcium level of 11 mg/dL during a preventive medicine visit. She is otherwise healthy and takes no medications. There is no family history of endocrine disease. Serum phosphorus is 2.4 mg/dL, and the PTH level is 90 pg/mL. Sestamibi scan shows persistent uptake in the region of the inferior lobe of the thyroid on the right. Cervical ultrasonography demonstrates a 15-mm ovoid hypoechoic solid soft-tissue mass immediately adjacent and lateral to the inferior pole of the right thyroid lobe. Which of the following is the most appropriate treatment recommendation for this patient?
- A. Observation and repeat laboratory studies in 6 months
 - B. Begin daily oral furosemide
 - C. Begin saline and bisphosphonates intravenously
 - D. Begin daily cinacalcet
 - E. Targeted parathyroidectomy with ioPTH monitoring
6. A 35-year-old woman is seen in clinic because of weight gain and abnormal hair growth. She has gained 15 kg in 6 months, most notably in her torso. She denies increased appetite and has not changed her daily activity patterns. She has been emotionally labile, and her previously regular menses have become irregular (periods are shorter or missed altogether). On examination, she has truncal obesity and hirsutism. The most likely primary cause of her symptoms is due to hyperfunction of which one of the following?
- A. Pituitary basophils
 - B. Pulmonary enterochromaffin (Kulchitsky) cells
 - C. Adrenal medullary cells
 - D. Adrenal cortical cells
 - E. Ovarian epithelial cells
7. A 45-year-old male is referred for clinic for a left-sided adrenal mass. Serum metanephrines are markedly elevated and is scheduled for a laparoscopic left adrenalectomy. Prior to proceeding to the operating room, what intervention should be performed?
- A. Left-sided adrenal biopsy to rule out cancer
 - B. Beta-blockade until the patient is not tachycardic and then the addition of an alpha blocker
 - C. Alpha-blockade and then the addition of beta-blockade 10 days prior to surgery
 - D. Hydration followed by beta-blockade
 - E. No further intervention is required. Proceed with surgery.
8. Which of the following statements is false?
- A. The arterial blood supply is from the superior adrenal artery branches from the inferior phrenic artery, the middle adrenal artery arises from the aorta, and the inferior adrenal artery is a branch from the renal artery.
 - B. The right adrenal vein drains directly into the inferior vena cava, and the left adrenal vein drains into the left renal vein.
 - C. The cortex is derived from the mesoderm, and the medulla arises from the neural crest cells.

- D. The zona glomerulosa responds to ACTH by converting pregnenolone to 17-hydroxypregnenolone.
 - E. The zona fasciculata secretes cortisol.
9. Which of the following statements about adrenal incidentalomas is true?
- A. 50% of incidentally discovered adrenal masses are nonfunctioning adenomas.
 - B. 20% are subclinical CS.
 - C. 5% are PHEOs.
 - D. Biopsy should be performed to rule out ACC in all cases.
 - E. If the mass is nonfunctional but is >2 cm, surgical resection is indicated.
10. A 32-year-old man presents to the emergency department with left flank pain. A CT scan demonstrates a nonobstructing ureteral stone. Which of the following would not be consistent with a diagnosis of MEN1?
- A. A serum calcium level of 11.3 mg/dL with a PTH of 220 pg/mL
 - B. A Marfanoid body habitus
 - C. CT findings of a multiple 1- to 2-cm masses in the head, body, and tail of the pancreas
 - D. Review of systems positive for galactorrhea
 - E. A family history of PHP

Answers and Explanations

1. Answer: E

This patient should undergo a thyroid lobectomy. Even though an FNA showing follicular cells is only 5% likely to be a malignancy, most endocrine surgeons would recommend excision because of that concern. Radioactive iodine is inappropriate because it would destroy normal thyroid tissue and leave the nodule. Suppression with levothyroxine to suppress TSH to below normal limits is associated with accelerated osteoporosis and cardiac irregularities. Suppression to within normal range could be a temporizing maneuver. Incisional biopsy and enucleation are inappropriate because neither will allow examination of the interface between the nodule and normal thyroid and potentially not allow the diagnosis of a follicular variant of papillary thyroid carcinoma. Total thyroidectomy is unnecessarily aggressive. For more information on this topic, please see the section on Thyroid Nodule.

2. Answer: D

The patient has Graves' disease. Initial treatment should be with antithyroid medication to suppress thyroxine production. Radioactive iodine as the first line of treatment is inappropriate because as many as 75% of patients have been reported to have sustained remission after 3 to 6 months of treatment with antithyroid drugs. Early operation is too aggressive when nonoperative methods of treatment are available. Propranolol may be used as an adjunct to antithyroid medications, but used alone does not help suppress the thyrotropin receptor antibodies that are responsible for Graves' disease. The highest rates of remission are associated with elimination of these antibodies. Thyroxine suppression will be ineffective

because the patient already has high levels of T4. For more information on this topic, please see the section on Treatment under the heading “Graves’ Disease.”

3. Answer: C

Papillary carcinoma is the most common thyroid cancer, accounting for approximately 85% of cases, with the least aggressive course. Follicular carcinoma is the second most common, accounting for approximately 10% of cases, with a slightly more aggressive course. FNA cytology alone cannot distinguish between follicular adenoma and carcinoma. The diagnosis requires histologic evaluation of a surgical specimen. MTC is a neuroendocrine tumor of the C cells of the thyroid gland. Patients with advanced disease may present with flushing or diarrhea secondary to hormone secretion by the tumor. Medullary carcinoma is the only thyroid cancer that reliably expresses a tumor marker, calcitonin. Thyroglobulin levels may be elevated in benign thyroid disease and are not reliably elevated in follicular or papillary carcinomas, and therefore not useful as a tumor marker. Anaplastic carcinoma is the least common but most aggressive form of thyroid cancer with a dismal prognosis. For more information on this answer, please see the section on Thyroid Carcinoma.

4. Answer: C

This patient has tertiary hyperparathyroidism after a renal transplant. What was a secondary hyperparathyroidism from renal failure progressed to tertiary once the secondary cause was corrected with a renal transplant. He now has autonomously functioning parathyroid tissue causing hypercalcemia. Treatment should focus on curative intent. Cinacalcet is effective only in secondary hyperparathyroidism. The hypercalcemia is not severe enough to warrant resuming dialysis, but does put stress on the transplanted kidney, so observation is not recommended. An operation is indicated, with the four-gland exploration, subtotal parathyroidectomy, with thymectomy being the operation of choice. All parathyroid glands are abnormal, so even if only two are identified on preoperative imaging, the rest need to be identified and removed, except for a small portion of one. For more information on this topic, please see the section on Clinical Presentation and Evaluation under the heading “Secondary and Tertiary Hyperparathyroidism.”

5. Answer: E

This patient has early sporadic PHP. Although she is asymptomatic, she meets the National Institutes of Health consensus criterion for parathyroid operation of age <50. She localized preoperatively to an abnormal right inferior parathyroid gland, so she is a candidate for a targeted approach to parathyroidectomy using a focal exploration and ioPTH monitoring. Four-gland exploration would also be an appropriate answer if this had been an option and would be the appropriate next step if the ioPTH did not decrease as expected. For more information on this answer, please see the section on Primary Hyperparathyroidism.

6. Answer: A

This patient has symptoms and signs of hypercortisolism (CS). The most common cause of CS in adults is an ACTH-secreting tumor of the pituitary basophils (CD). Women in the third and fourth decades of

life are the typical patients. CD accounts for 70% of cases of CS. Bronchial carcinoid tumors (arising from Kulchitsky cells) are a source of ectopic ACTH production. Ectopic ACTH syndrome causes about 15% of CS in adults. The adrenal medulla does not produce glucocorticoids; tumors of the medulla are PHEOs and produce excess catecholamines. A tumor of ovarian epithelial cells could lead to menstrual irregularities through excess sex steroid production but would not produce hypercortisolism. For more information on this topic, please see the section on Diagnosis of Cushing's Syndrome.

7. Answer: C

This patient has been diagnosed with a left-sided PHEO. It is appropriate to proceed with surgical intervention. However, it is essential to make sure that the patient is adequately prepared for surgery with alpha-blockade, usually with either phenoxybenzamine or doxazosin, prior to surgery. Once adequate blockade has been achieved, beta-blockade should be added 10 days prior to surgery along with aggressive hydration. For more information on this topic, please see the section on Medulla: Pheochromocytoma.

8. Answer: D

The zona glomerulosa produces and secretes mineralocorticoids. The zona reticularis converts pregnenolone to 17-hydroxypregnenolone. For more information on this answer, please see the section on Physiology: Adrenal Cortex.

9. Answer: C

Five percent of incidental adrenal masses are PHEOs even in the absence of clinical signs of PHEO. Eighty percent of incidentally discovered adrenal masses are nonfunctional adenomas. Five percent of incidentally discovered adrenal masses will have subclinical CS. Biopsy of the adrenal gland should never be performed. Resection should be performed if the mass is >4 cm as the risk of malignancy when the mass is over 4 cm in size. For more information on this topic, please see the section on Incidentally Discovered Adrenal Mass.

10. Answer: B

This patient presents with nephrolithiasis. The MEN syndrome type 1 includes PHP, pituitary adenoma, and duodenopancreatic NETs. With PHP, the serum calcium and PTH levels are elevated. In MEN1, NETs can be found in the duodenum and pancreas and are frequently multifocal. A prolactin-secreting pituitary tumor can cause galactorrhea. PHP is the most highly penetrant manifestation of MEN1 and would be expected in the family history. A Marfanoid body habitus is characteristic of MEN2B and would not be consistent with a diagnosis of MEN1. For more information on this topic, please see the section on Multiple Endocrine Neoplasia Syndrome Type 1.

Liver and Spleen

Jesse Clanton, Christine E. Van Cott, Rajalakshmi N. Warriar, Gina L. Adrales, and Adnan Alseidi

LIVER ANATOMY

Although anatomy remains pivotal to the treatment of almost any surgical disease, nowhere does this relationship become as important as when approaching surgical liver disease. The liver is the largest single gland in the body. In the average adult, it weighs approximately 1,200 to 1,600 g. It is located below the diaphragm, with its greatest mass to the right of the midline but does extend, to a variable degree, into the left upper quadrant. In the cranial–caudal axis, the liver extends from about the fourth to fifth intercostal space on both sides to just below the costal margin on the right. It is covered by a tough, fibrous Glisson’s capsule, which extends into its parenchyma along penetrating vessels, such as the porta hepatis. Except for the bare area, located over its posterior surface near the vena cava, and the gallbladder bed, the liver is invested in peritoneum. Folds or reflections of this peritoneum are named “ligaments.” These ligaments, such as the falciform, coronary, and triangular ligaments, attach the liver to the diaphragm and the anterior abdominal wall. Another reflection of the peritoneum is the gastrohepatic ligament (lesser omentum), which extends from the liver to the lesser curvature of the stomach and the first part of the duodenum.

The liver enjoys a dual blood supply from the hepatic arterial and portal venous systems. Twenty-five percent of blood flow to the liver comes from the hepatic arterial system, whereas the rest comes from the portal veins. The hepatic arterial system can be variable; up to 40% of cases have some variation from the “traditional” branching of the arterial system (Figure 20-1). These variations can be either accessory vessels (an aberrant vessel in addition to the normal branching vessel) or replaced vessels (an aberrant vessel that is present in the absence of the normal branching vessel), or both. The portal vein represents the confluence of drainage from the bowel (superior mesenteric vein) and the spleen (splenic vein). The liver itself has right, middle, and left hepatic veins, which drain directly into the inferior vena cava.

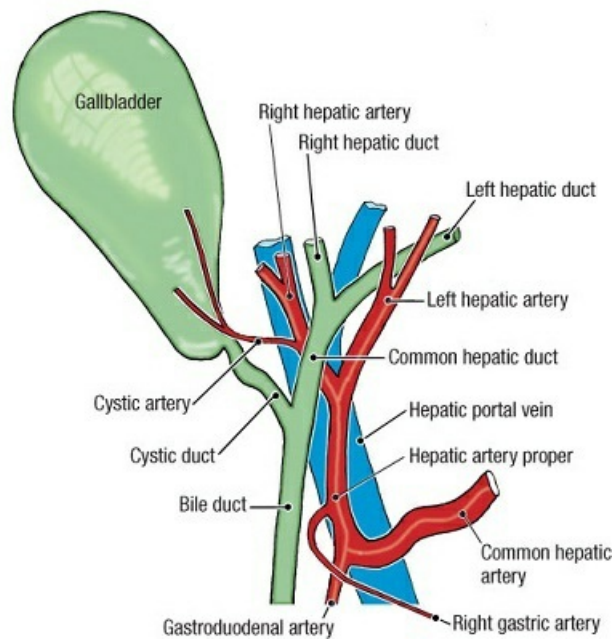

Figure 20-1 Arterial anatomy of the liver. Closeup of structures contained in the hepatoduodenal ligament. Tributaries of bile duct and branches of common hepatic artery. (Reprinted with permission from Sauerland EK, ed. *Grant's Dissector*. 12th ed. Baltimore, MD: Lippincott Williams & Wilkins; 1999:66.)

In 2000, the International Hepato-Pancreato-Biliary Association adopted a coherent and universal terminology for liver anatomy on the basis of the work of James Cantlie and the anatomists Couinaud and Healey. This classification divides the liver into right and left hemilivers, further dividing the right hemiliver into anterior and posterior sections, whereas the left hemiliver is divided into medial and lateral sections (Figures. 20-2 and 20-3). The liver is then finally divided into eight separate segments, each with its own circulation and biliary drainage. Terminology for hepatic resections was also standardized (Figure 20-3).

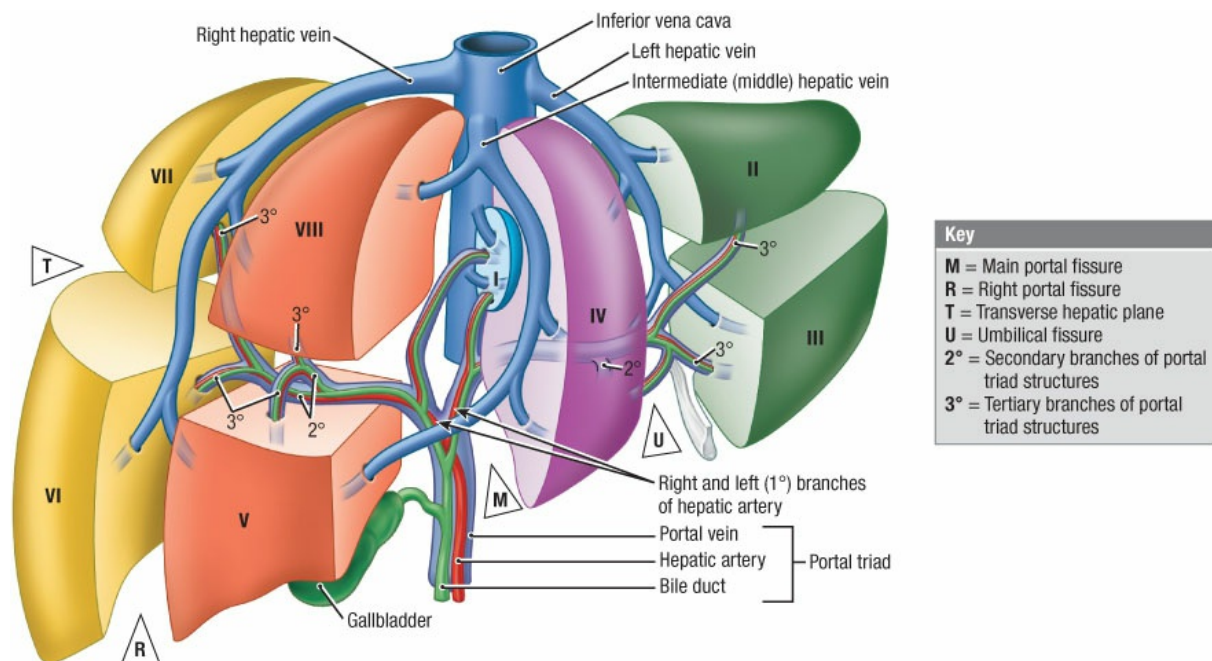

Figure 20-2 Couinaud segmental anatomy, anterior view. (Reprinted with permission from Agur AMR, Dalley AF. *Grant's Atlas of Anatomy*. 14th ed. Philadelphia, PA: Wolters Kluwer; 2017:344.)

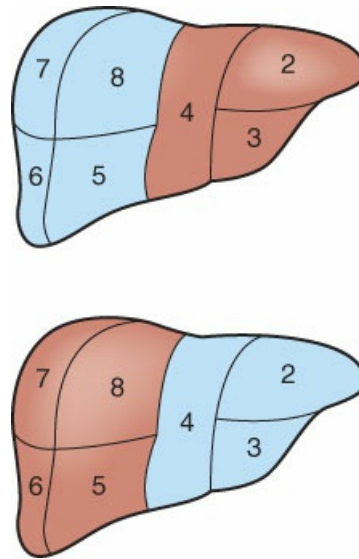

Figure 20-3 First-order division. **Top,** Left hepatectomy or left hemihepatectomy. **Bottom,** Right hepatectomy or right hemihepatectomy. (Reprinted with permission of Dr. Steven Strasberg. Copyright: Washington University, St. Louis, MO.)

LIVER PHYSIOLOGY

The functional unit of the liver is the lobule. On the periphery of each lobule lie hepatic arterial and portal venous branches. Centrally lies a draining hepatic vein. Blood from the terminal portal venules and hepatic arterioles will converge in the hepatic sinusoids, with which each hepatocyte has intimate contact, and drain centrally into the hepatic venule (Figure 20-4).

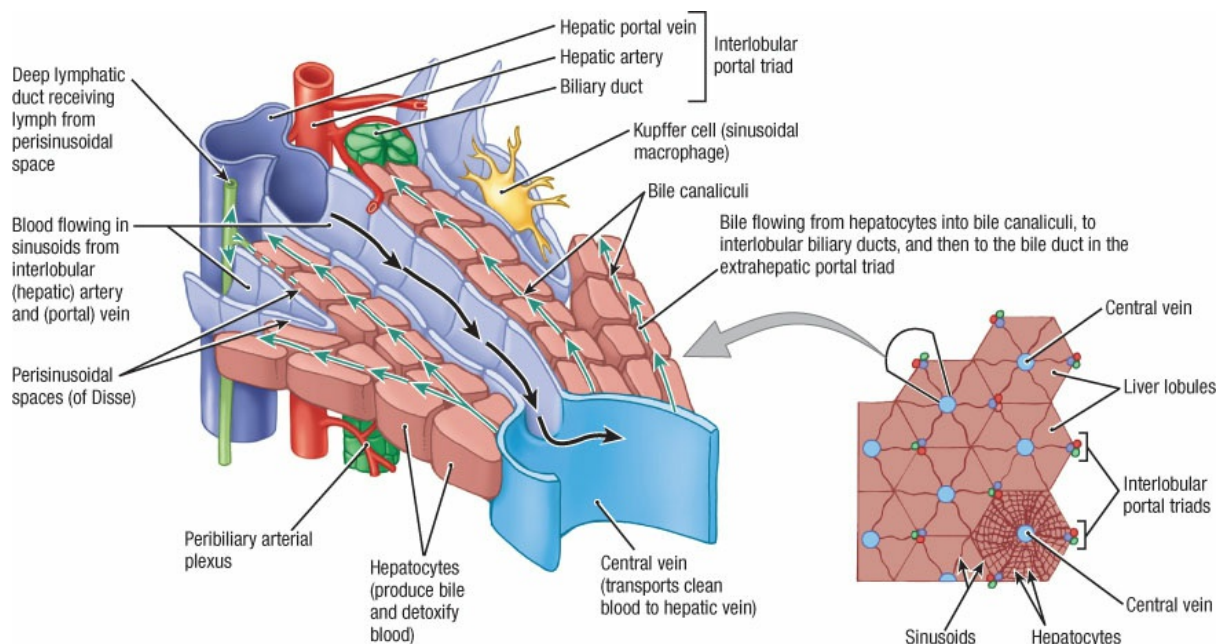

Figure 20-4 Flow of blood and bile in the liver. (Reprinted with permission from Agur AMR, Dalley AF.

Major hepatic functions include protein synthesis, energy metabolism, detoxification, bile production, and immune reticuloendothelial function. However, many other functions, some not very well understood, also exist. The hepatocyte, which is the principal cell of the liver, accounts for most metabolic activity. These cells continually divide and can potentially reproduce the entire cell mass of the liver every 50 days. The cells are aligned in a single layer along the hepatic sinusoids, and they transport essential substrates and hormones intracellularly. The hepatocytes then transport metabolic products either back into the plasma or into the bile canaliculus, which is positioned on the opposite side of this single layer of cells. In this way, the hepatocyte monitors and regulates plasma levels of proteins and ensures that metabolic requirements are met.

The liver also performs many important immunologic functions. Kupffer cells line the vascular endothelium and are in close proximity to hepatocytes. These macrophages represent 80% to 90% of the fixed macrophages of the body and are subject to frequent turnover.

LIVER INJURIES

Despite the substantial protection afforded by the ribs and abdominal musculature, the liver can be injured by penetrating trauma or blunt force injury. A focused assessment is done to detect liver injury, with sonography in trauma, ultrasound study, or computed tomography (CT) scan being the usual modalities utilized for the purpose, whereas hemodynamic instability is the major reason for operative intervention (See Chapter 9.).

HEPATIC TUMORS, CYSTS, AND ABSCESES

With the increased availability and the use of abdominal imaging techniques, including CT scanning, asymptomatic and incidental liver abnormalities are discovered with greater frequency. Careful patient assessment is needed because incidental benign liver tumors and cysts are common and usually require no specific therapy. On the contrary, some benign liver tumors are resected, if feasible, even in the asymptomatic patient. An important principle is to avoid liver biopsy early in the workup of a newly discovered liver mass in an otherwise asymptomatic patient. Needle biopsy is usually not necessary to determine the most likely diagnosis. It is subject to sampling error and may introduce the additional risks of bleeding or tumor seeding in a patient who might undergo tumor resection regardless of the biopsy result. Needle biopsy may be appropriate when the nature of an unresectable tumor remains unknown despite imaging and laboratory tests.

Benign Tumors

Hemangioma

Cavernous hemangioma of the liver is the most common benign liver tumor and occurs in as many as 1% to 20% of the general population. These are probably congenital lesions and are embryologic hamartomas (benign tumors with two distinct cell types). Microscopic evaluation shows endothelial vascular spaces separated by fibrous septa. These lesions may enlarge over the lifetime of an individual. They are five times more common in women, and some findings suggest hormonal responsiveness, including enlargement during pregnancy. Cavernous hemangiomas that are larger than 10 cm are defined as giant hemangiomas. Hemangiomas are often incidental findings and require no specific therapy. Liver function tests are usually

normal. Ultrasonography may be diagnostic, showing characteristic focal hyperechoic abnormalities. Contrast-enhanced CT imaging usually shows a progressive peripheral-to-central prominent enhancement and a central hypodense region.

Most patients are asymptomatic at presentation and remain so in follow-up. Longitudinal studies assessing long-term (>10 years) follow-up in patients with giant cavernous hemangiomas confirm the absence of spontaneous hemorrhage and/or rupture in most. Occasionally, patients with very large hemangiomas have pain, and surgical resection may be considered. Many of these patients have another cause of their pain.

Focal Nodular Hyperplasia

Focal nodular hyperplasia (FNH) is a well-circumscribed benign lesion, usually found incidentally. Classic findings are a central scar with fibrous septae and nodular hyperplasia. Unlike hepatic adenoma, bile ducts are scattered throughout. Liver function tests are usually normal. These tumors do not have malignant potential and are rarely associated with rupture or hemorrhage.

The major issue in managing FNH lies in differentiating it from hepatic adenoma and hepatocellular carcinoma. CT scanning may demonstrate a classic central stellate scar in larger lesions. Ultrasonography with Doppler may show a characteristic spoke-wheel vascular pattern. Magnetic resonance imaging (MRI) scans are most helpful when characteristic patterns of enhancement are seen on arterial, venous, and equilibrium phases. Core-needle biopsy may distinguish this tumor from hepatic adenoma in some but not all in cases.

FNH is a benign, regenerative process and should be treated conservatively when the diagnosis is established by imaging. Its growth is not altered by hormonal or oral contraceptive use. When symptoms are present, evaluation should be carried out to exclude other causes.

Hepatic Adenoma

A hepatic adenoma is a benign tumor that usually occurs in young women between 30 and 50 years of age. Most patients have a history of estrogen exposure, usually in the form of long-standing use of oral contraceptives and occasionally from estrogen replacement therapy. These tumors grossly appear as solitary, unencapsulated masses. Microscopically, they appear as sheets of hepatocytes without portal triads or bile ducts.

CT scanning usually shows a solid hypodense lesion, sometimes with evidence of adjacent hemorrhage (Figure 20-5). ^{99m}Tc sulfur colloid scanning usually shows a corresponding filling defect because these tumors do not contain Kupffer cells and do not take up this tracer. MRI is excellent for characterizing hepatic adenomas, and heterogeneity is the hallmark feature. Needle biopsy may help establish the diagnosis. Sampling error can make it difficult to distinguish hepatic adenoma from FNH or hepatocellular carcinoma on the basis of needle biopsy alone.



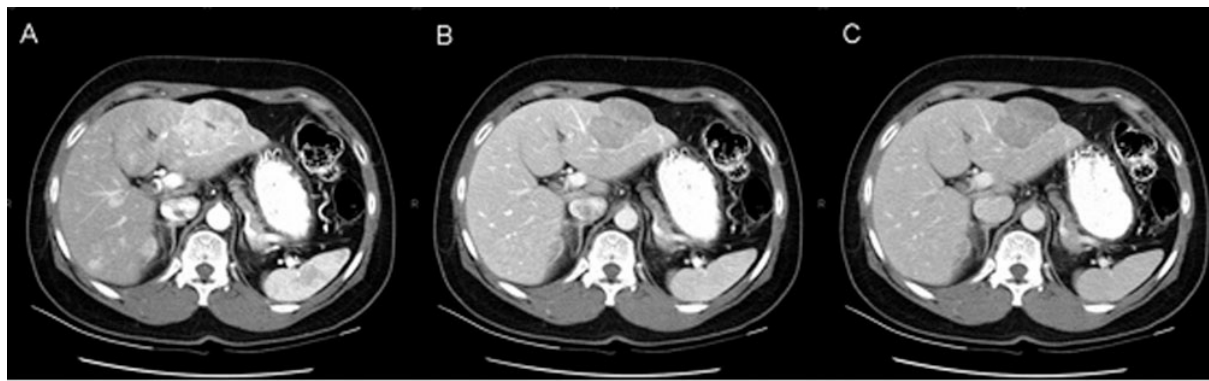

1A



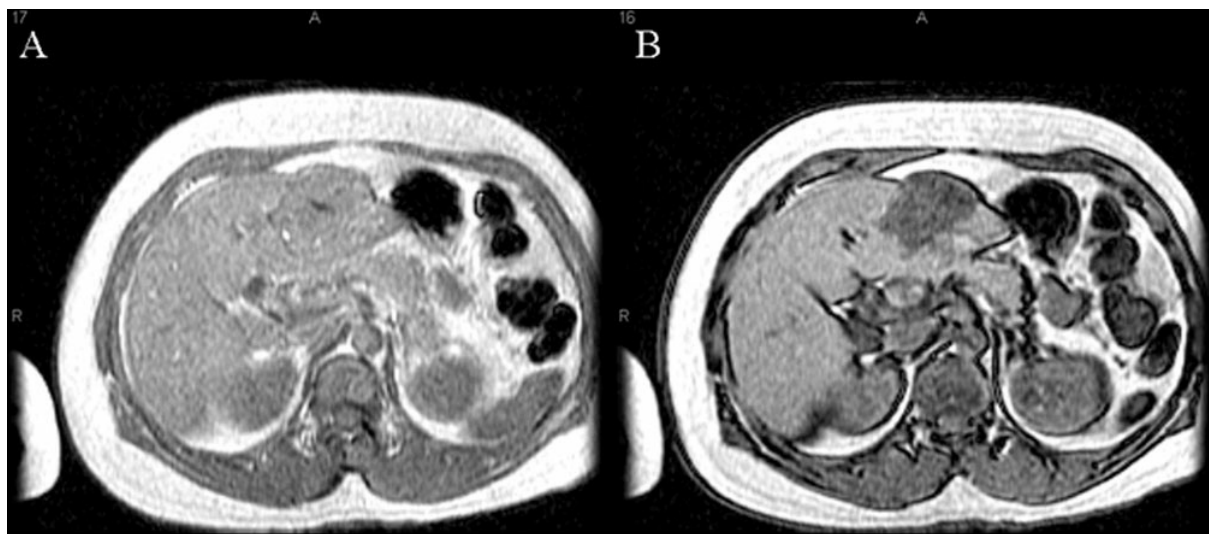

1B

Figure 20-5 1A, Three-phase CT scan of a hepatic adenoma. A: arterial phase; B: portal phase; C: venous phase. 1B, In-phase (A) and out-of-phase (B) Magnetic Resonance Imaging of the same hepatic adenoma. As a result of the high fat content of the lesion, the signal cancels out on the out-of-phase image. The lesion, therefore, appears to be nonenhancing. (Reprinted with permission from Mulholland MW, Lillemoe KD, Doherty GM, et al, eds. *Greenfield's Surgery*. 4th ed. Philadelphia, PA: Lippincott Williams & Wilkins; 2006:962.)

Although operative intervention has traditionally been the standard because of the risk of bleeding or malignant transformation, current data have been able to more specifically outline which adenomas harbor risk to the patient and which can be monitored. Discontinuation of oral contraceptives may result in shrinkage of these tumors and is often attempted first in asymptomatic and incidentally found lesions. Others will need close follow-up or even excision. Surgical resection is generally considered in patients deemed high risk for complications. Hepatic adenomas can expand and bleed in 20% to 40% of cases, with higher rates seen in women with long-term contraceptive use, pregnancy, and tumors larger than 5 cm. This is true especially if no regression is seen on the withdrawal of exogenous hormonal therapy. Bleeding with shock may require emergency operation in some patients, whereas others can be resuscitated, embolized, and undergo delayed elective surgery. To assess the risk of malignant degeneration, a biopsy is needed. Beta-catenin activation on pathologic evaluation is considered a high-risk subtype for malignant transformation, and operative intervention is recommended. Women with a history of hepatic adenoma should use alternate methods of

contraception and avoid subsequent use of oral contraceptives.

Malignant Tumors

Hepatocellular Carcinoma

Hepatocellular carcinoma (HCC), or hepatoma, accounts for more than 90% of all primary liver malignancies. This tumor usually occurs in patients with underlying liver disease (70% to 80%). It occurs at high rates in areas where hepatitis B is endemic. Although cirrhosis from any cause appears to be associated with the development of HCC, it is also found at increased rates in noncirrhotic chronic carriers of hepatitis B and hepatitis C. Alcohol intake and obesity-related nonalcoholic steatohepatitis are other risk factors. Because of the high risk of developing HCC, it is recommended that all cirrhotics should undergo biannual screening ultrasound to evaluate for new liver lesions.

HCC is suspected in any patient with known cirrhosis and sudden clinical decompensation, including worsening jaundice, encephalopathy, or increasing ascites. HCC should be included in the differential diagnosis for any solid liver tumor. Alpha-fetoprotein is a α_1 -globulin serum marker that is elevated in 60% to 80% of patients with HCC. This tumor marker may also be elevated to 200 to 400 mg/dL in patients with cirrhosis who do not have a hepatoma. Elevations 500 to 1,000 mg/dL or higher are almost always associated with HCC.

Any mass larger than 1 cm in a patient with cirrhosis must be investigated for possible HCC. When HCC is suspected, ultrasound, CT, or MRI may show the tumor mass. A typical vascular pattern of contrast enhancement on early arterial phase images followed by washout with residual ring enhancement on delayed imaging is diagnostic (Figure 20-6). A biopsy should be considered only if the typical pattern is not seen.

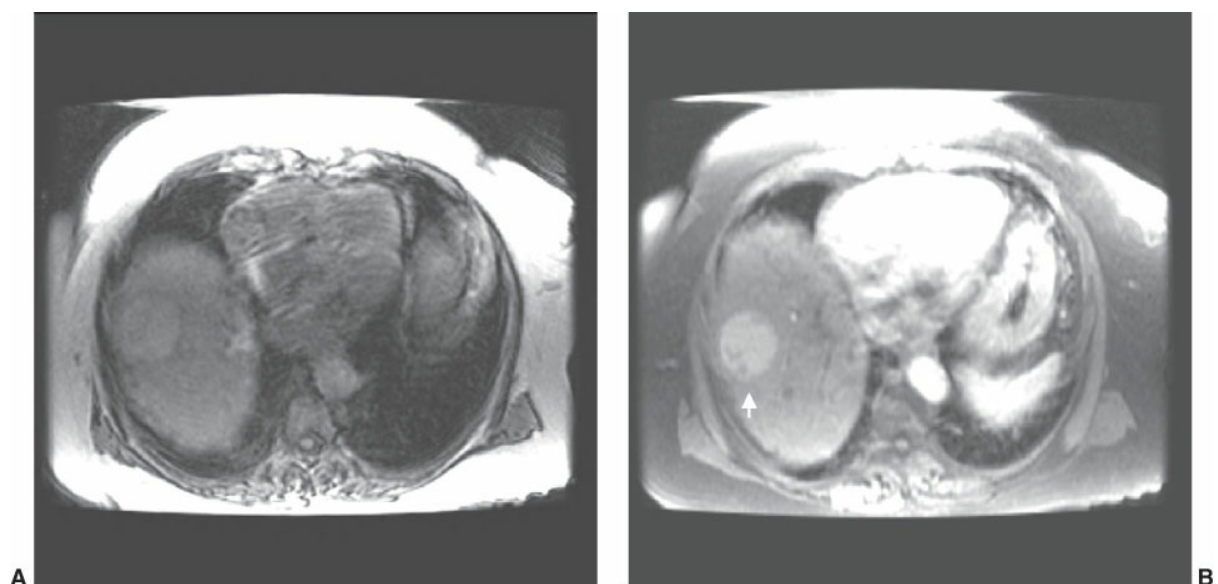

Figure 20-6 Hepatocellular carcinoma. A 4-cm lesion in hepatic segment VIII seen before (A) and after (B) the administration of gadolinium contrast on T1-weighted magnetic resonance images. (Reprinted with permission from Schiff ER, Sorrell MF, Maddrey WC, et al, eds. *Schiff's Diseases of the Liver*. 10th ed. Philadelphia, PA: Lippincott Williams & Wilkins; 2007:chap 4.)

HCC has a propensity for vascular invasion, particularly into portal venous tributaries, and the likelihood of vascular invasion increases with increasing tumor size. The number of nodules, size, and the presence of vascular invasion are important determinants of stage and prognosticators of outcome in these patients.

The treatment for HCC depends on the size of the tumor and the extent of underlying liver disease (Table 20-1). There are multiple different treatment guidelines for the treatment of HCC, including those from the National Comprehensive Cancer Network, Barcelona Clinic Liver Cancer Group, and American Association for the Study of Liver Disease, as well as several other European and Asian organizations, with no single set of guidelines being universally accepted. For patients without cirrhosis, liver resection with clear margins is the standard. Unfortunately, surgical resection is often very risky because of the underlying cirrhosis that is common in patients with HCC. Although it is possible to remove as much as 70% of the normal hepatic parenchyma at liver resection, the presence of cirrhosis limits the regenerative capacity of the liver. No specific studies conclusively determine the extent of hepatic parenchyma that can be safely resected in a cirrhotic patient, and most surgeons attempt only small peripheral wedge or segmental resections in this setting.

TABLE 20-1 Treatments for Hepatocellular Carcinoma

Resection
Transplantation
Transarterial chemoembolization
Ablation
Cryoablation
Radiofrequency ablation
Laser photocoagulation
Microwave ablation
Ethanol injection
Chemotherapy
Observation/supportive care

TACE, transarterial chemoembolization.

Liver transplantation is appropriate for some patients with HCC because it removes the malignant tumor, eliminates possible sites of recurrence in the remaining diseased liver, and provides hepatic replacement in patients who usually have severely limited hepatic reserve in addition to their tumor. Limitations to the use of liver transplantation in the treatment of patients with HCC include the limited number of donor livers for transplantation and the high cost of this treatment modality. Strict criteria (Milan Criteria: single tumor <5 cm or up to three tumors all $\leq$ 3 cm; no vascular invasion) have been developed to guide the use of transplantation for HCC.

Other strategies for the local treatment of HCC attempt to destroy tumor cells by thermal ablation, heating tumors above 100°C. Examples of such technologies include radiofrequency ablation (RFA) and

microwave ablation (MWA). Noncurative strategies include chemoembolization and radioembolization. Chemoembolization involves the infusion of chemotherapy (usually doxorubicin [Adriamycin]) combined with embolic particles, either gelatin foam or glass microspheres, administered directly to the tumor through the hepatic artery, whereas radioembolization involves the delivery of Y90 (yttrium 90) using glass beads. The latter is not a true embolization, as the beads are small enough that the arterial supply is not occluded. This approach takes advantage of the preferential arterial blood supply of HCC, whereas normal hepatocytes receive 70% of their blood and 50% of their oxygen delivery from the portal venous system. Directly administering these therapies allows for higher doses of chemotherapy or radiation with fewer side effects, as the liver breaks down metabolites prior to entering the systemic circulation.

When patients with HCC and cirrhosis undergo successful tumor resection, the remaining liver is the most common site of future recurrence ($\geq 50\%$ of patients), probably because similar etiologic factors are present in the remaining liver (e.g., hepatitis with the formation of second primary lesions) and also from satellite lesions that were not detected at initial resection. The other sites of tumor metastasis include lung and bone. Brain and intraperitoneal metastases are less common.

Cholangiocarcinoma

Cholangiocarcinoma arises from the mucosa of the biliary tree (see Chapter 16) and may present in the periphery of the liver, centrally within the liver, or in the extrahepatic bile ducts. The location determines the nature of the symptoms experienced by the patient. Peripheral tumors may be asymptomatic, whereas central or hilar tumors (Klatskin tumor) may cause obstructive jaundice from biliary obstruction. There is often no visible tumor mass on CT scan, whereas magnetic resonance cholangiopancreatography may show missing segments of the central biliary tree, and endoscopic retrograde cholangiopancreatography may only demonstrate a bile duct stricture. Jaundice with dilated intrahepatic ducts and a small gallbladder is strongly suggestive of a hilar or central cholangiocarcinoma. These cancers are treated with liver resection. Other rare primary tumors of the liver include angiosarcoma and epithelioid hemangioendothelioma.

Metastatic Tumors

The most common malignant tumors found in the liver are metastatic, most commonly from a GI source. Among all patients who die of cancer, 30% to 40% have hepatic metastases at autopsy. When hepatic metastases are the only site of metastatic disease, treating the tumors in the liver often confers a survival benefit. This approach is clearly established for colorectal carcinoma, where successful resection of metastatic foci can result in 5-year survival rates of 55% to 65% in properly selected patients. Other cancers that may exhibit a liver-only metastatic pattern are neuroendocrine tumors and GI stromal tumors. On rare occasions, hepatic metastases from other sites (breast, melanoma) may be resected for cure in highly selected patients.

With colorectal cancer metastases, patients with fewer and smaller tumors, low carcinoembryonic antigen levels, a longer (>1 year) disease-free interval, no extrahepatic disease, and node-negative primaries have the best outcomes from liver resection. Surgeons are now more aggressive in treating colorectal metastases because hepatic resection for colorectal cancer now carries a very low mortality rate, and, with the advent of several new and effective chemotherapy drugs, long-term survival is reported with multiple tumors in both lobes and even extrahepatic disease.

Although resection of hepatic metastases may afford long-term survival, most patients (60% to 70%) have

a recurrence of colorectal carcinoma, and the residual liver is the most common site of recurrence. For this reason, resected patients require careful selection and close follow-up. Ablative therapy techniques (MWA and RFA) have been used for metastatic tumors. The precise role of ablative therapy in the management of hepatic tumors remains to be fully defined and, although generally considered inferior to hepatic resection, remains an option for tumors not amenable to surgical excision.

Hepatic Cysts

Simple Cysts and Polycystic Liver Disease

Cysts of the liver are common and are identified more frequently with the increased use of CT to investigate many abdominal conditions. Liver cysts may be congenital or acquired, and the latter may be neoplastic or infectious. Simple cysts occur in as many as 10% of patients. Most are small, asymptomatic, contain clear serous fluid, and do not communicate with the biliary tree. When multiple, they usually number up to three or four and are scattered throughout the liver.

Simple cysts (Figure 20-7) may occasionally become quite large and be associated with pain, early satiety because of the mass effect, or segmental biliary obstruction from pressure effects. Intracystic bleeding may occur with larger cysts, resulting in symptoms and difficulty differentiating this entity from neoplastic or infectious cysts. Needle aspiration may provide temporary relief of symptoms from simple cysts, but the cyst almost always recurs. For this reason, standard treatment for clearly symptomatic cysts includes surgical unroofing.

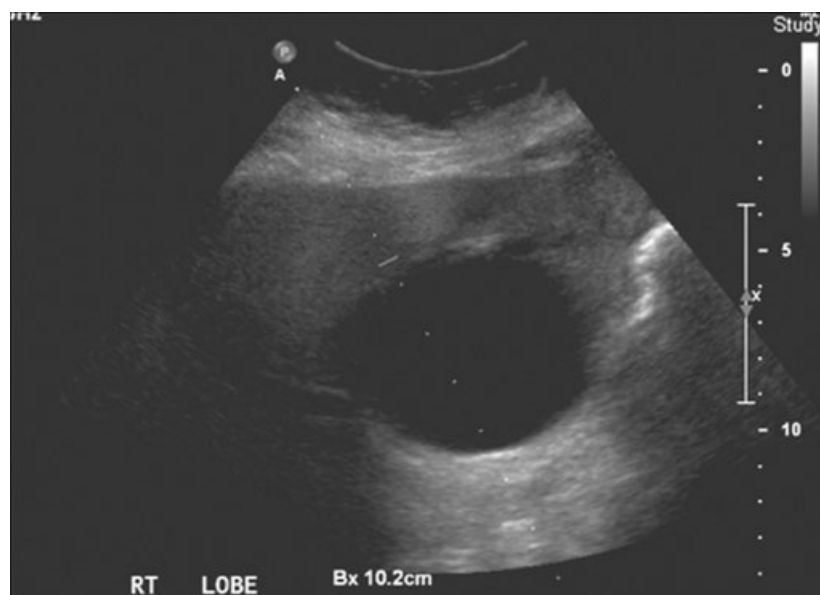

Figure 20-7 Simple liver cyst.

Polycystic liver disease (Figure 20-8) is an autosomal dominant disorder that causes multiple cysts that are microscopically similar to simple cysts. Unlike simple cysts, however, these cysts are numerous, and progressive enlargement is the norm. Additionally, patients with polycystic liver disease often have polycystic kidney disease that may progress to end-stage renal disease. The hepatic cysts in this condition may be treated with resection of the dominant area of cystic involvement. Simple cyst unroofing alone is rarely effective

because of extensive involvement. In severe cases, especially when hepatic synthetic function is abnormal, transplantation is an option.



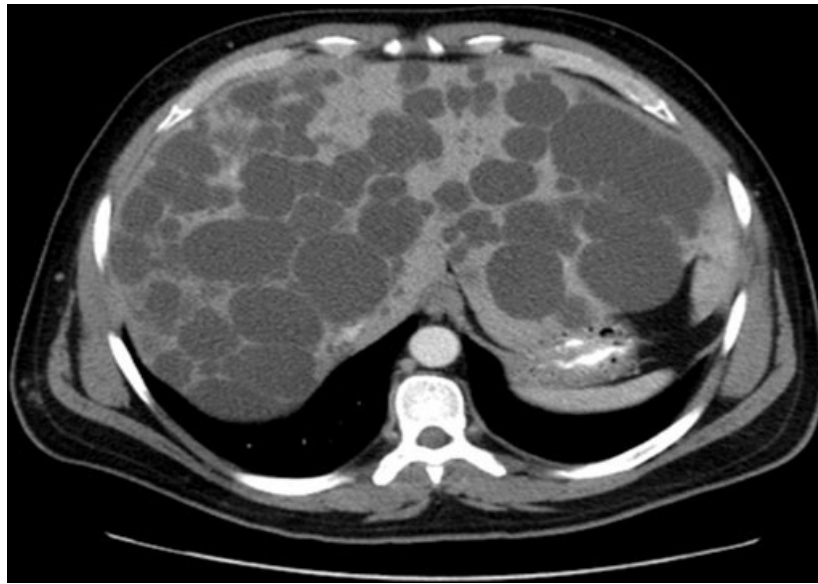

Figure 20-8 Polycystic disease.

Cystic Neoplasms

Neoplastic cysts of the liver (cystadenoma or cystadenocarcinoma) are rare. Cystadenomas occur mainly in women over 40 years of age, tend to recur, and have the potential for malignant transformation. These cystic tumors are usually single and large (>10 cm), have multiple septations and thin walls, and contain mucinous fluid. Ultrasound and CT scans may show internal echoes consistent with septations or papillary growths within the cyst. Mural nodules may be seen. Cyst walls, septations, and mural nodules may enhance with contrast on CT scan.

Because of the malignant potential of these lesions, the preferred treatment is surgical excision. Nonresectional procedures, including marsupialization (creation of a pouch), drainage into the peritoneal cavity, and drainage into the GI tract, are contraindicated because of a high rate of cyst recurrence and infection, as well as the inability to completely eliminate the risk of malignant potential.

Hepatic Abscesses

Pyogenic Abscess

Patients with bacterial liver abscess usually have right upper quadrant pain, fever, and leukocytosis. The alkaline phosphatase level is elevated in most patients. Ultrasound imaging usually shows a hypoechoic mass, often associated with a hyperechoic wall. CT usually shows a fluid density lesion, which may have a hypervascular wall. Although hepatic abscess may develop as a consequence of hematogenous seeding from any site, most result from a GI (i.e., diverticulitis or appendicitis) or biliary tract source of infection.

Percutaneous aspiration and drain placement aid in the diagnosis and resolution of the infectious process. Antimicrobial therapy is directed by the results of blood and abscess cultures. Biliary stenting may be required if biliary obstruction contributed to the abscess formation. The source of the bacteria should be identified and

treated.

Amebic Abscess

Although rare in the United States, amebic liver abscess is relatively common in regions endemic for amebiasis, including Central and South America. For this reason, it should be considered in immigrants from, or travelers to, these regions. Liver abscess occurs in as many as 10% of patients with amebiasis and the liver is one of the most common sites of extraintestinal infection. Antiamebic antibodies can be found in almost all patients with infection and is a useful test in patients who are not from endemic areas (many patients from endemic areas without active amebiasis will test positive). Percutaneous aspiration shows a sterile fluid that has a characteristic “anchovy paste” appearance. These abscesses respond dramatically to metronidazole. Unlike pyogenic abscesses, they do not require percutaneous drainage.

Hydatid Cysts

Hydatid cystic disease occurs when humans become infected with a parasite, either *Echinococcus granulosus* or *Echinococcus multilocularis*, and become an accidental, intermediate host. The normal life cycle of this parasite involves sheep and carnivores (wolves or dogs). Humans are infected by contact with dog feces. The most common infecting organism is *E. granulosus*, which forms unilocular cysts that may develop in any organ, but occur within the hepatic parenchyma two-thirds of the time, and which may grow as large as 10 to 20 cm. Within the larger cysts are multiple daughter cysts that contain innumerable protoscoleces. This disease is commonly manifested by complex liver cysts, which may result in compression of normal liver tissue, secondary pyogenic infection, or biliary fistula with extension into the chest, bronchial tree, or peritoneal cavity.

The diagnosis should be suspected in any patient with a liver cyst (Figure 20-9) who has lived in an endemic region (Mediterranean countries, the Middle and Far East, East Africa, South America, and Australia). Calcifications may be seen on imaging and may be indicative of long-standing indolent infection. Eosinophilia may be seen in one-third to one-half of patients. The diagnosis of echinococcal infection is confirmed by serologic testing.

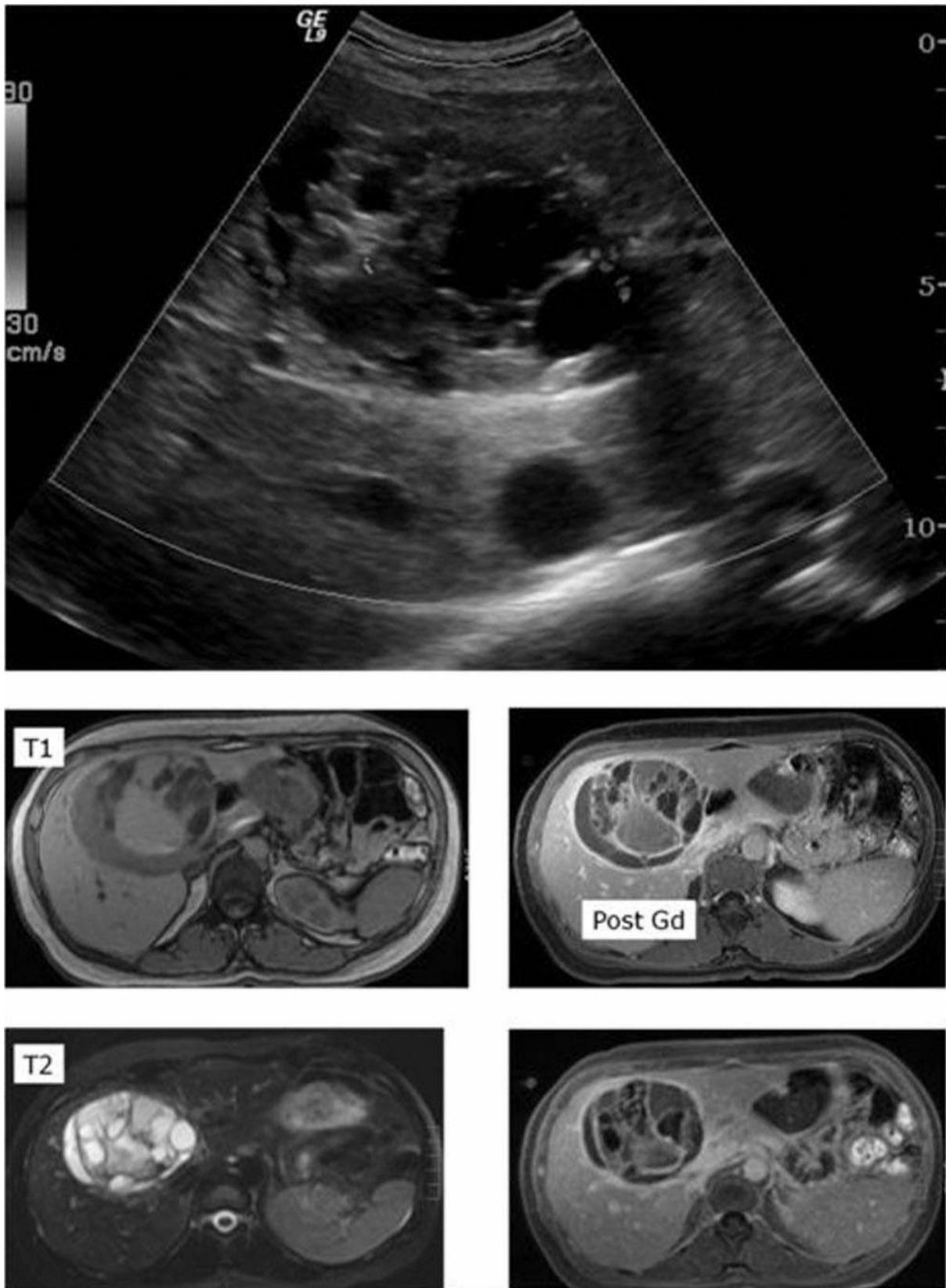

Figure 20-9 Hydatid liver disease. Hydatid cyst ultrasound (upper row) and magnetic resonance imaging (lower two rows).

If the diagnosis is suspected, *diagnostic* needle aspiration or biopsy should be avoided because these

approaches may result in the seeding of protoscoleces throughout the abdominal cavity and possibly in anaphylaxis and shock. After the diagnosis is established, treatment is based on cyst characteristics, including location, size, and any complications caused by the cyst. Antiparasitic therapy with albendazole is initiated for small, unilocular cysts, and this therapy alone may be successful in controlling further growth and spread of the disease.

Surgery remains the most effective treatment for larger cysts with biliary communication. The goals of surgery are to remove the parasites and to treat the biliary complications of the disease (fistula). Conservative surgery may be performed to remove the cyst contents and inactivate protoscoleces through the use of scolicalid agents. The prevention of intraoperative spillage, which can lead to intraperitoneal recurrence of hydatid cyst disease, is the critical component of the procedure. Treatment by percutaneous aspiration was discouraged in the past but has now been shown to be successful for selected patients with unilocular cysts in the hands of experienced operators. Using real-time imaging, cysts are percutaneously punctured, aspirated, injected with a scolicalid agent, and then reaspirated.

PORTAL HYPERTENSION AND ASSOCIATED COMPLICATIONS

Portal hypertension is defined as an abnormally high pressure in the portal vein or its tributaries estimated by the hepatic venous pressure gradient (HVPG). The portal circulation is shown in Figure 20-10. Mild portal hypertension is defined as HVPG >5, but <10 mm Hg and those with clinically significant portal hypertension are defined by an HVPG $\geq$ 10 mm Hg.

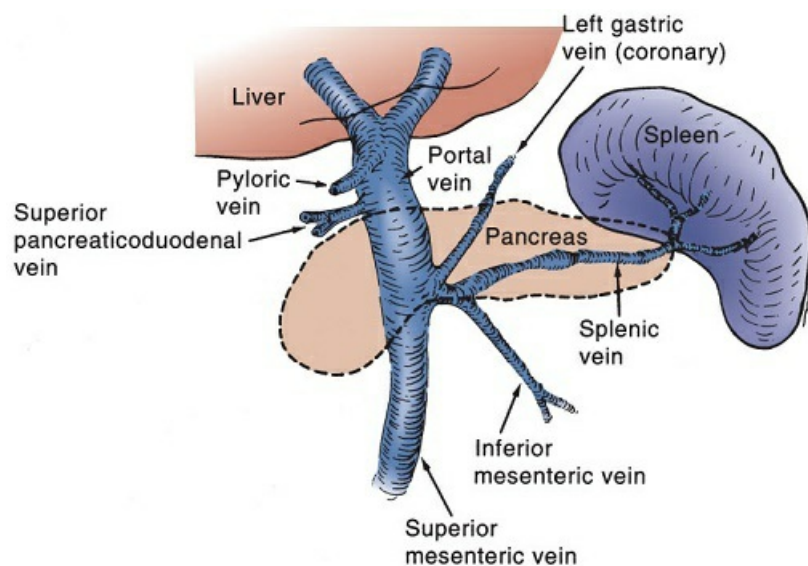

Figure 20-10 Anatomy of the portal circulation. (Reprinted with permission from Rikkers LF. Portal hypertension. In: Goldsmith HS, ed. *Practice of Surgery: General Surgery*. Vol 3. 1st ed. Philadelphia, PA: Harper & Row; 1981:chap 4.)

Portal hypertension may occur because of a variety of causes, which can be divided into prehepatic, hepatic, and posthepatic etiologies (Table 20-2). Cirrhosis causes approximately 90% of all portal hypertension in the United States. Most cases of cirrhosis are caused by hepatitis C, chronic ethanol ingestion, and obesity. Other hepatic causes of portal hypertension include viral hepatitis, primary sclerosing cholangitis,

primary biliary cirrhosis, and fatty liver disease, among others. Prehepatic causes often involve thrombosis of the portal circulation, such as the portal vein or the splenic vein. Portal vein thrombosis accounts for 50% of cases of portal hypertension in children, often the consequence of umbilical venous catheterization in infancy. Portal hypertension occasionally results from excessive inflow, such as with a large arteriovenous fistula to a portal vein tributary.

TABLE 20-2 Causes of Portal Hypertension

Prehepatic Etiologies
Portal vein thrombosis
Splenic vein thrombosis
Portal/splenic arteriovenous fistula
Splenomegaly
Hepatic Etiologies
Cirrhosis (viral, alcoholic, etc.)
Viral hepatitis
Primary sclerosing cholangitis
Primary biliary cirrhosis
Nonalcoholic fatty liver disease
Schistosomiasis
Congenital hepatic fibrosis
Nodular regenerative hyperplasia
Hepatic toxicity (amiodarone, arsenic, methotrexate, copper, vitamin A, etc.)
Infiltrative liver disease (sarcoidosis, amyloidosis, Gaucher disease, myeloproliferative disorders, etc.)
Posthepatic Etiologies
Budd-Chiari syndrome
Inferior vena cava obstruction/web
Congestive heart failure
Constrictive pericarditis
Severe tricuspid regurgitation

NAFLD, nonalcoholic fatty liver disease.

Alternatively, obstruction of hepatic venous outflow can transmit high pressure to the portal vein. The best-known example of outflow obstruction is the Budd-Chiari syndrome of hepatic venous occlusion, which can result from various thrombotic states or from vascular webs in the vena cava. Congestive heart failure, constrictive pericarditis, and severe tricuspid regurgitation are rare causes of portal hypertension in adults. Schistosomiasis is the most common worldwide cause of presinusoidal portal hypertension but is not found in

the United States.

Compensation for elevated portal venous pressure occurs in part by dilation of the portal venous tributaries and in part by the development of collateral channels to the systemic venous system. Collateral portosystemic channels form at sites where portal and systemic veins normally meet (Figure 20-11). These sites include the submucosal veins of the esophagus, which communicate with the azygous system and produce esophagogastric varices; the hemorrhoidal veins, which communicate with the iliac system and produce anorectal hemorrhoids; the umbilical vein, which communicates with veins of the anterior abdominal wall that form the caput medusae; and retroperitoneal veins, which communicate with the vena cava. Adhesions to the abdominal wall may also carry large portosystemic collateral veins.

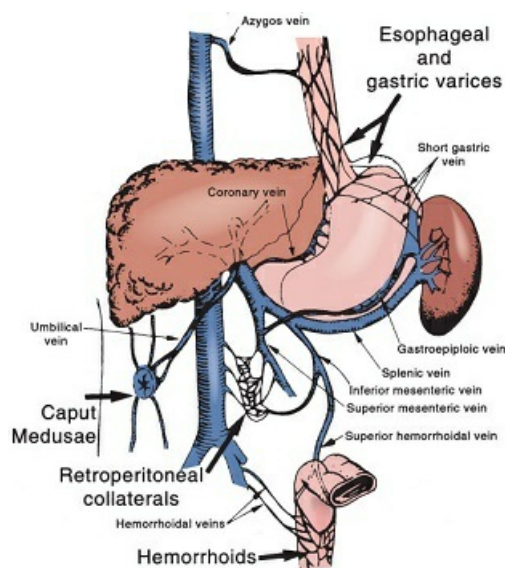

Figure 20-11 Sites of portal systemic collateralization. (Reprinted with permission from Rikkers LF. Portal hypertension. In: Goldsmith HS, ed. *Practice of Surgery: General Surgery*. Vol 3. 1st ed. Philadelphia, PA: Harper & Row; 1981:chap 4.)

Surgery in patients with portal hypertension represents a formidable challenge and should be undertaken only for well-considered indications. Specific problems include bleeding from collateral vessels, hemodynamic abnormalities related to drainage of large volumes of ascites, and postoperative hepatic decompensation related to general anesthesia. A number of scoring systems have been used to predict mortality from the complications of portal hypertension, with or without operative therapy; these include the Modified Child-Pugh Classification and Model for End-Stage Liver Disease (MELD) score (Table 20-3), and are discussed further in subsequent sections of this chapter.

TABLE 20-3 Two Models Used for Predicting Survival in Patients with Liver Disease (Child-Pugh Score and Model of End-Stage Liver Disease)	
Models for Predicting Survival in Patients with Decompensated Cirrhosis	
CPS	MELD Score
Points Given	$MELD = 3.8 \log^e TB + 11.2 \log^e INR + 9.6 \log^e Cr + 6.4$

	1	2	3	Variables
Bilirubin (mg/dL)	<2	2–3	>3	TB = Serum total bilirubin (mg/dL)
Albumin (g/dL)	>3.5	2.8–3.5	<2.8	INR = International normalized ratio
Prothrombin time(s)	1–3	4–6	>6	Cr = Serum creatinine (mg/dL)
Ascites	None	Mild	Mod	
Encephalopathy	None	Grade I–II	Grade III–IV	Rules
				Any lab value <1 is rounded to 1.
				Serum creatinine >4 or hemodialysis is rounded to 4.
				Scores range from 6 (least ill) to 40 (most ill)
				All scores >40 are given a score of 40.
				For age ≤12, use the PELD score instead.
				A modification for cancer patients exists.
	Classification			
	A	B	C	
Total points	5–6	7–9	>9	

CPS, Child–Pugh score; MELD, model for end-stage liver disease; PELD, pediatric end liver disease.

Adapted from Pugh RN, Murray-Lyon IM, Dawson JL, et al. Transaction of the oesophagus for bleeding oesophageal varices. *Br J Surg.* 1973;60(8):646–649. Copyright © 1973 British Journal of Surgery Society Ltd. Reprinted by permission of John Wiley & Sons, Inc.

Adapted from Pugh RN, Murray-Lyon IM, Dawson JL, et al. Transaction of the oesophagus for bleeding oesophageal varices. *Br J Surg.* 1973;60(8):646–649. Copyright © 1973 British Journal of Surgery Society Ltd. Reprinted by permission of John Wiley & Sons, Inc.

Adapted with Kamath PS, Wiesner RH, Malinchoc M, et al. A model to predict survival in patients with endstage liver disease. *Hepatology.* 2001;33(2):464–470. Copyright © 2001 American Association for the Study of Liver Diseases. Reprinted by permission of John Wiley & Sons, Inc.

Complications of portal hypertension include ascites, hepatic encephalopathy, GI variceal bleeding, hepatorenal syndrome (HPS), hydrothorax, spontaneous bacterial peritonitis (SBP), hepatopulmonary syndrome, and portopulmonary hypertension. The evaluation and management of variceal bleeding, ascites, and encephalopathy will be considered in detail.

Variceal Bleeding

Bleeding from esophageal varices is the complication associated with the greatest mortality. The fraction of cirrhotic patients with esophageal varices is not known, but only approximately 30% of patients who have varices will experience bleeding.

Esophageal varices are submucosal veins in the short gastric and coronary to azygous collateral venous routes that become dilated and fragile in the presence of portal hypertension. Gastric varices may also be present and are somewhat more difficult to treat. Although variceal bleeding is known to occur when the portal systemic pressure gradient exceeds 12 mm Hg, and the risk of variceal rupture varies directly with intraluminal pressure, the exact causes of rupture at a given time are unknown.

Variceal bleeding is a life-threatening complication of portal hypertension. Therapy is directed at cessation of acute bleeding and prevention of recurrent bleeding.

Cessation of Acute Bleeding

The mortality rate per admission for variceal bleeding exceeds 20% and emphasizes the need for rapid,

aggressive management. The ABCs of acute resuscitation apply here as in any ill or injured patient. The airway is secured, oxygen is administered, and hemoglobin–oxygen saturation is monitored closely. The initial goal of treatment is volume resuscitation with large-bore intravenous lines to maintain tissue perfusion. Lost blood is replaced with blood and components with the goal of restoring adequate circulatory volume while avoiding excessive volume replacement with crystalloid solutions that may promote ascites formation and also rebleeding, because variceal pressure varies directly with central venous pressure. Urinary output is the best clinical measure of adequate circulatory resuscitation and perfusion. For this reason, a urinary catheter is placed early in the resuscitation, and hemoglobin and coagulation factors are monitored frequently to determine the adequacy of blood component therapy. Short-term antibiotic prophylaxis is also utilized because of the risk of infection in these critically ill patients.

It is critical to establish the diagnosis of variceal bleeding and exclude other causes of GI hemorrhage early in the course of management so that therapy can be directed properly and specifically. Although the diagnosis of cirrhosis and portal hypertension can often be made from the history and physical examination (showing stigmata of portal hypertension such as temporal muscle wasting, parotid enlargement, spider angiomas, gynecomastia, testicular atrophy, ascites, and splenomegaly), numerous studies show that as many as half of acute upper GI bleeding episodes in cirrhotic patients originate from nonvariceal sources such as peptic ulcer disease and Mallory-Weiss mucosal tears at the gastroesophageal junction. For this reason, upper GI endoscopy is essential to determine the source of bleeding and is performed as early as possible after the onset of bleeding. During endoscopy, the diagnosis is made by visualizing the bleeding varix or by documenting the presence of varices and the absence of other bleeding sources.

Pharmacologic Therapy

As pharmacologic therapy for variceal hemorrhage is usually well tolerated with limited adverse effects, even if there is a nonvariceal cause of bleeding, treatment with vasoactive agents is initiated before the diagnosis of variceal bleeding is confirmed. Various agents are used.

Intravenous somatostatin acts promptly to reduce variceal bleeding by splanchnic vasoconstriction and decrease of portal venous flow. Somatostatin diminishes or halts variceal bleeding in more than 50% of patients and has few clinically significant side effects. Intravenous vasopressin or terlipressin also acts by splanchnic vasoconstriction, but in prospective randomized trials they were not as effective as somatostatin in controlling variceal hemorrhage. Also, the vasoconstrictive effect of vasopressin is not limited to the splanchnic circulation and may cause serious ischemic complications such as myocardial infarction and limb ischemia in patients with atherosclerotic disease. As the simultaneous infusion of nitroglycerin with vasopressin ameliorates these complications and may help stop variceal bleeding, the two drugs are usually used in combination.

Endoscopic Therapy

Endoscopic therapy should be done within 12 hours of presentation and is effective in approximately 80% of patients with acute variceal hemorrhage. Endoscopic sclerotherapy and band ligation are the two principal procedures that are used.

In endoscopic sclerotherapy, small volumes of caustic solutions are injected either into or adjacent to varices to induce edema and scarring and obliterate the variceal lumen.

To accomplish luminal obliteration of the varix without many of the complications of sclerotherapy, band ligation of varices is now generally used. This treatment is similar to the banding of internal hemorrhoids. Banding is at least as effective as sclerotherapy in the cessation of acute variceal hemorrhage, without the potential morbidity, and has become the preferred form of endoscopic therapy in acute bleeding.

One limitation to both forms of endoscopic therapy is that the varices must be seen clearly for accurate and safe treatment. Massive active bleeding that fills the lumen of the esophagus may preclude endoscopic therapy. Another limitation of endoscopic therapy is that it is much more difficult to apply safely to gastric varices than to esophageal varices.

Luminal Tamponade

When both pharmacologic and endoscopic treatments fail to control variceal hemorrhage, luminal tamponade can be used. The Sengstaken-Blakemore tube (Figure 20-12) is one specific device available for luminal tamponade, but a number of other tubes with various modifications are available. All of these devices have a distal port to evacuate the luminal contents of the stomach, a large round balloon that once inflated and placed on traction on the gastric fundus occludes the submucosal veins that approach the esophagus, and a more proximal cylindrical balloon to provide direct tamponade to the esophageal varices.

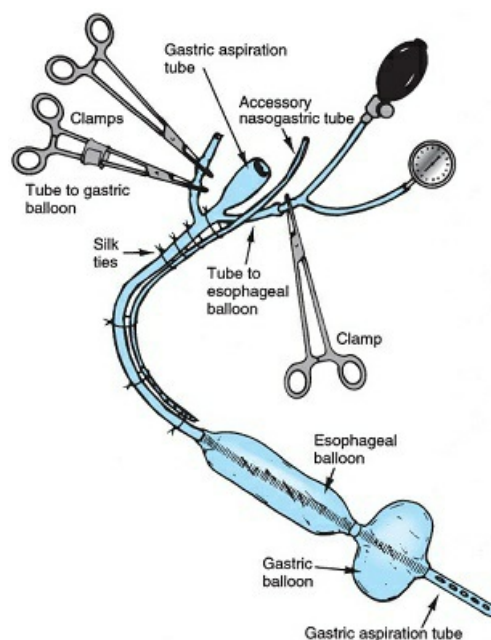

Figure 20-12 Sengstaken-Blakemore tube.

When properly applied, luminal tamponade effectively controls variceal bleeding in approximately 90% of cases. A number of serious complications may occur, including aspiration, airway obstruction, and esophageal injury (ulceration, necrosis, and rupture). The placement and maintenance of these tubes requires experience and a very strict protocol. Because rebleeding occurs in half of patients when tamponade is released, and because tamponade can be applied only for a relatively short period of 24 to 36 hours because of the risk of tissue necrosis, subsequent measures are needed for further treatment following the use of tamponade.

Transjugular Intrahepatic Portosystemic Shunt

A transjugular intrahepatic portosystemic shunt (TIPS) is an interventional radiologic procedure used to treat various complications of portal hypertension by decreasing portal pressure. It works by diverting blood from a portal vein branch to a hepatic vein, bypassing the liver and effectively creating a portacaval shunt within the liver. TIPS is accomplished successfully in approximately 95% of patients and, except in profoundly coagulopathic patients, is highly effective in controlling acute variceal hemorrhage.

After the acute variceal hemorrhage is controlled, attention is turned to correcting ascites, encephalopathy, and other problems, including infection and malnutrition. As the risk of repeated bleeding approaches 70% once variceal bleeding has occurred, therapies to prevent recurrent variceal hemorrhage should be initiated following the index bleeding episode.

Prevention of Recurrent Variceal Hemorrhage

A number of options are available to prevent recurrent bleeding. The choice of therapy for an individual patient depends on several factors, including the etiology of liver disease and an estimation of the functional reserve of the liver. The Modified Child-Pugh classification (Table 20-3) uses readily available clinical information to make this estimation. CT angiography (Figure 20-13) may be utilized to show the portal venous anatomy, the presence of portal or splenic vein thrombosis, and the anatomy of interest when surgical shunts are considered.



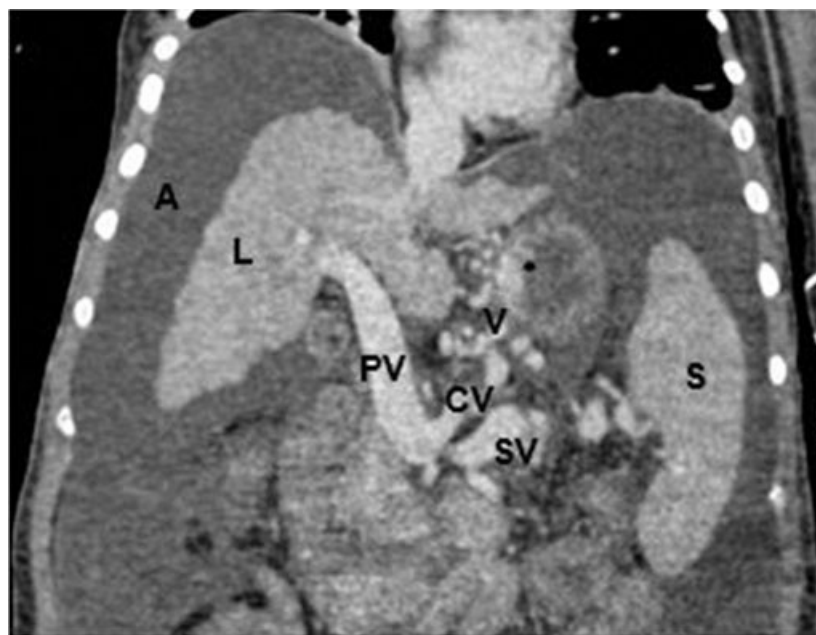

Figure 20-13 Computed tomography angiography showing findings of portal hypertension and portal venous anatomy including a shrunken, cirrhotic liver (*L*), splenomegaly (*S*), ascites (*A*), esophageal varices (*V*), portal vein (*PV*), splenic vein (*SV*), and coronary vein (*CV*).

Options for the prevention of recurrent variceal bleeding include medical, endoscopic, radiologic, and surgical therapy. Medical therapy centers on the use of β -blockade to decrease portal venous flow and is commonly used as an adjunct to other treatments. The choice among the more invasive options should consider the functional hepatic reserve, the reliability of the patient to return for additional studies and treatment, and the patient's ongoing access to prompt medical care.

Endoscopic therapy (Figure 20-14) is often used as primary treatment, regardless of the status of hepatic reserve, and TIPS is used increasingly as definitive therapy, either primarily or after failure of endoscopic therapy. The incidence of rebleeding is higher with endoscopic therapy than with TIPS, whereas the incidence of encephalopathy is greater (approaching 30%) with TIPS than with endoscopic therapy. TIPS has the added problem of a high rate of thrombosis because of intimal hyperplasia along the intrahepatic course of the metallic shunt. Stenosis or occlusion occurs in more than half of patients by 1 year after TIPS placement, with an 18% to 30% incidence of recurrent variceal hemorrhage. Despite these drawbacks, the long-term survival is comparable for the two. Both of these modalities require long-term surveillance.

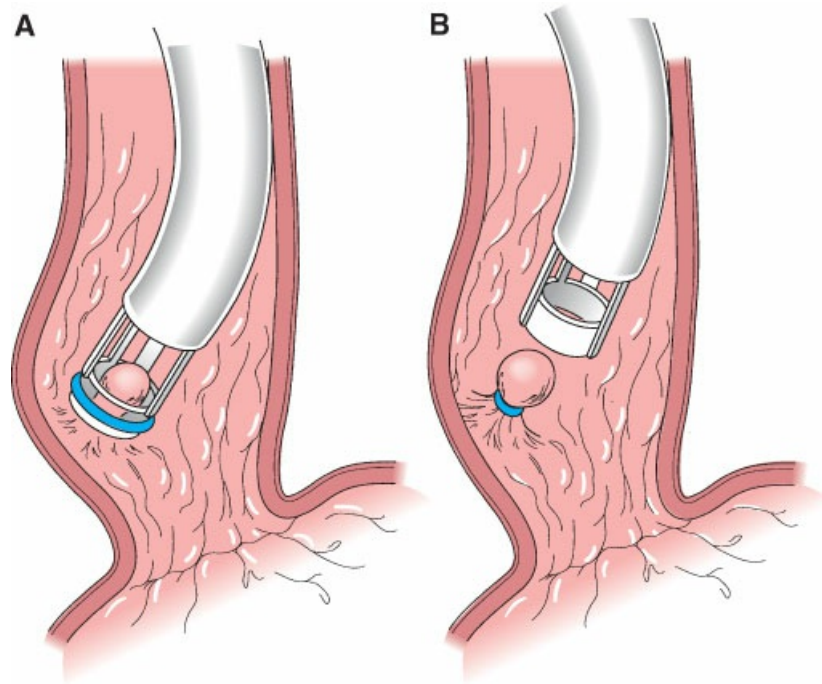

Figure 20-14 Endoscopic ligation of esophageal varices. The device used for ligation is based on the standard Barron-type ligator for the treatment of anal hemorrhoids. The esophageal varix is drawn up into the ligating device with suction (A), and the base of the varix is ligated with an O-ring (B). Up to six varices can be treated at a single session. (Reprinted with permission from Mulholland MW, Lillemoe KD, Doherty GM, et al, eds. *Greenfield's Surgery: Scientific Principles and Practice*. 4th ed. Philadelphia, PA: Lippincott Williams & Wilkins; 2006:940.)

Surgical shunts, although more invasive and associated with greater initial procedural risk, have excellent long-term patency with a low risk of recurrent bleeding. Nonselective central shunts allow portal blood to bypass the metabolic actions of the liver, and the resulting amino acid imbalances that may occur are believed to play an important role in the development of hepatic encephalopathy. Surgical shunts are now utilized far less frequently than in prior eras because of high morbidity and more readily available radiologic options. Although liver transplantation is performed for liver failure and not for variceal bleeding, all patients classified as Child's C should undergo transplant evaluation.

Prognosis

Regardless of the choice of therapy for patients with bleeding varices, the most important predictor of long-

term survival is the functional reserve of the liver. Because cirrhosis tends to progress relentlessly, only 50% of patients who have had variceal bleeding survive for 5 years without liver transplantation.

Ascites

Ascites is the accumulation of serous fluid in the peritoneal cavity. In portal hypertension, ascites forms as a result of increased hydrostatic pressure and decreased colloid oncotic pressure caused by deficient protein production. This situation favors transudation of fluid out of the vascular space, into the hepatic parenchyma, and ultimately into the peritoneal cavity. The renin–angiotensin–aldosterone system is involved, as are mediators, including nitric oxide, atrial natriuretic peptide, and prostaglandins. Ascitic volumes of 1,500 mL or more are detected with physical findings, including dependent dullness to percussion and the presence of a fluid wave. Ultrasonography or CT can detect volumes as low as 100 mL.

Although portal hypertension caused by chronic liver disease is by far the most common cause of ascites, ascites may occur with a number of other conditions, including hypoproteinemic states (nephrotic syndrome, protein-losing enteropathy, malnutrition); heart failure; carcinomatosis; tuberculosis; pancreatic, chyle, or bile leakage; and collagen-vascular diseases. The differential diagnosis emphasizes the need for diagnostic paracentesis in the patient with newly diagnosed ascites. Studies on the fluid should include cytology, cell count and differential, amylase, triglyceride and protein levels, pH, and cultures.

In patients with portal hypertension related to cirrhosis and without complicating features, the cell count and differential of ascitic fluid usually shows a predominance of monocytes, with a total neutrophil cell count below 250 cells/mL. Cytology shows non-neoplastic cells, amylase level and triglyceride levels are less than or equal to serum levels, and bacterial and fungal cultures are negative. The pH is usually 7.3 or greater in noninfected ascites, and the protein content is usually <2.5 g. Serum-ascites albumin gradient is ≥ 1.1 g/dL with portal hypertension and <1.1 g/dL with other causes.

Morbidity from ascites caused by portal hypertension may be substantial. Umbilical, groin, and other abdominal wall hernias can enlarge dramatically with the added pressure of ascites. The skin overlying hernias can become thinned and ulcerated; rupture of the skin may occur and has been associated with a high mortality rate.

SBP occurs in approximately 10% of cirrhotic patients with ascites. It is usually associated with an ascitic fluid white blood cell (WBC) count of more than 250 cells/mL and a predominance of neutrophils. Most infections are monomicrobial with enteric organisms. The mechanism of inoculation is debated, with theories including gut bacterial translocation, seeding of ascites from other sources, and impaired reticuloendothelial clearance of portal bacteremia. Mortality rate is 50% within 1 year. SBP is treated with aggressive antibiotic therapy, and secondary peritonitis caused by perforation of an abdominal viscus or other etiology must be excluded.

Acute renal failure in patients with ascites rarely occurs spontaneously but may be precipitated by the overzealous use of diuretics. The more typical scenario is the development of HRS. The decreased circulating plasma volume in patients with significant ascites leads to decreased renal blood flow, increased circulating levels of aldosterone, and redistribution of renal blood flow. Although HRS is classically characterized by oliguria and low urinary sodium concentration in the presence of progressively raising plasma creatinine, it remains a diagnosis of exclusion. Thus, acute tubular necrosis and other causes of prerenal disease must

remain within the differential diagnosis. There is no clear evidence to show that HRS represents anything other than profound prerenal azotemia secondary to intravascular volume depletion. Renal histology shows no pathognomonic changes. Liver transplantation is the best treatment; vasodilators, octreotide, and alpha-adrenergic agonists (midodrine) have been used with limited success.

Medical management effectively controls ascites in more than 90% of patients. Fluid intake is moderately restricted, and sodium intake is limited to <40 mEq/day. Diuresis begins with spironolactone, an aldosterone antagonist, to promote sodium excretion. The dose is gradually increased until urinary excretion of sodium exceeds that of potassium. If further diuresis is necessary, loop or thiazide diuretics are added.

When the ascitic volume severely limits respiration or mobility and rapid decompression is needed, therapeutic paracentesis is performed. Large volumes of ascites (8 to 10 L) can safely be removed in one session. During paracentesis, albumin is administered intravenously (8 g/L removed) to replace protein and avoid hypovolemia.

Rarely, when medical measures and paracentesis fail, more invasive treatment is required. Two types of surgical shunt procedures have been utilized for the control of ascites. Peritoneal venous shunts were popular in the 1970s but are used less frequently today. The shunt tubing, approximately the diameter of intravenous tubing, originates in the peritoneal cavity and runs subcutaneously to insertion in the internal jugular vein. When functioning properly, these devices restore circulating volume and enhance urinary output. Placement is technically simple, but peritoneal venous shunts have with them a number of complications, including infection, occlusion of the tubing by proteinaceous debris, congestive heart failure, and disseminated intravascular coagulation. Variceal bleeding may occur as a result of the increased venous pressure associated with increased circulating volume. No survival advantages to the use of these shunts over medical measures have been shown.

Portal systemic shunts (TIPS or surgically created) provide control of ascites by reducing portal pressure. TIPS has now replaced surgical shunting but is not always successful in controlling ascites and, as noted above, may precipitate the development of encephalopathy.

Hepatic Encephalopathy

Hepatic encephalopathy is a neuropsychiatric disorder that occurs commonly in patients with severe hepatic insufficiency. Clinical features include confusion, obtundation, tremor, asterixis, and fetor hepaticus, a sweet, slightly feculent smell of the breath noted in advanced liver disease. Four stages of encephalopathy are recognized: Stage I, mild confusion or lack of awareness; Stage II, lethargy; Stage III, somnolent but arousable; Stage IV, coma. Even with normal consciousness, patients with advanced liver disease show impaired psychomotor testing.

The pathogenesis of encephalopathy is not understood. A number of theories have been advanced, including increased circulating levels of nitrogenous toxins, particularly ammonia; the presence of false neurotransmitters such as aromatic amino acids; and the concerted effect of two or more metabolic abnormalities such as alkalosis, hypoxia, infection, and electrolyte imbalances. Ammonia is believed to have a key role. Ammonia in the gut normally enters the portal circulation and is converted to urea by the liver; with hepatocellular dysfunction and portosystemic collaterals (or shunts), ammonia enters the systemic circulation, crosses the blood–brain barrier, and induces neuronal edema.

Certain factors are known to precipitate encephalopathy, including infection, GI bleeding, constipation, dehydration, sedatives and opioids, metabolic disorders, and portosystemic shunts. In some cases, the ingestion of even modest amounts of dietary protein will induce encephalopathy.

The diagnosis of hepatic encephalopathy is made clinically. The serum ammonia level is often elevated in encephalopathic patients, but this test lacks sufficient specificity to be diagnostic. Certain electroencephalographic patterns are seen in encephalopathy, but are also not diagnostic. Other causes of mental status alterations must be excluded, including acute intoxication, organic brain syndrome and infection, head injury, or central nervous system tumor.

Encephalopathy is usually reversible with medical measures. Much of the treatment is empiric and not consistently supported by controlled trials. Any precipitating causes of encephalopathy such as infection should be sought and corrected. A number of pharmacologic agents are used to treat encephalopathy. Lactulose, a nonabsorbable disaccharide, is administered by mouth, nasogastric tube, or enema. Lactulose acts as a cathartic and also alters colonic pH, which traps ammonia in the lumen. Intraluminal antibiotics, including neomycin, metronidazole, and rifaximin, decrease ammonia production by reducing urease-producing bacterial flora. Zinc supplementation, benzodiazepine receptor antagonists, and probiotics have shown benefit for the treatment of encephalopathy in some trials.

END-STAGE LIVER DISEASE AND LIVER TRANSPLANTATION

End-stage liver disease occurs after repeated damage to the liver resulting in a progression from inflammation to fibrosis and cirrhosis. Liver transplantation is now considered standard treatment for many causes of acute and chronic liver failure. However, the physician must be aware of not only the risks and costs of the surgical procedure itself, but also the fact that there is limited organ availability and the procedure commits the transplant recipient to lifelong immunosuppressive therapy, with its own inherent risks. Thus, physicians must exercise careful judgment to determine which patients can be treated with medical measures or less complicated surgical procedures and which ones are likely to require transplantation because of disease progression.

Laboratory parameters may be altered depending on the etiology of liver disease. When cirrhosis has a hepatocellular cause, the prothrombin time is prolonged beyond 18 to 20 seconds (international normalized ratio [INR] ≥ 2.0). A serum albumin level of <2.5 to 3.0 g/L is associated with diminished hepatic synthetic reserve. Patients whose cirrhosis has a cholestatic etiology may have near-normal prothrombin times and serum albumin values of 3 g/L or greater. However, elevation of the serum bilirubin above 10 mg/dL suggests advanced liver disease in this group. Laboratory parameters are only guides to hepatic functional reserve and must be considered in the context of the clinical condition of the individual patient.

Patients who are under consideration for liver transplantation usually have irreversible hepatic failure for which there is no suitable alternative therapy. Liver transplantation in adults is generally performed for two major indications: chronic, progressive advanced liver disease and fulminant hepatic failure, the latter being present for about 5% or less of all liver transplants. For most patients, medical measures are tried initially to treat specific complications associated with cirrhosis and liver failure, and transplantation is considered only when these measures are not effective. When severe complications of end-stage liver disease such as hepatic

encephalopathy, intractable ascites (which may be associated with SBP), and variceal hemorrhage occur in the patient with known advanced liver disease, they serve as markers of declining hepatic functional reserve, and consideration is usually given to liver transplantation. Other indications include unresectable malignancies, usually in patients with some underlying liver disease, and inborn errors of metabolism in patients who may not have underlying cirrhosis. Table 20-4 lists contraindications to liver transplantation.

TABLE 20-4 Absolute Contraindications to Liver Transplantation

Uncontrolled sepsis
Extrahepatic malignancy
Active alcohol or substance abuse
Advanced cardiac or pulmonary disease

Chronic and Progressive Advanced Liver Disease

Chronic liver disease usually results from either hepatocellular injury (e.g., viral hepatitis, alcohol-induced injury) or cholestatic liver disease (e.g., primary biliary cirrhosis, sclerosing cholangitis) (discussed later). Because of the risks and expense associated with transplantation, patients are usually considered for this procedure when their 1-to 2-year survival rate is estimated at 50% or less. Although it is sometimes difficult to predict expected survival in patients with advanced liver disease, certain markers assist in this prediction. For example, in patients with chronic liver disease, clinical factors that indicate advanced liver disease include nutritional impairment and muscle wasting, hepatic encephalopathy, difficult-to-control ascites, variceal hemorrhage, and renal insufficiency.

In an effort to predict the mortality risk (without transplant or other intervention) for patients with chronic end-stage liver disease, MELD was developed (see Table 20-3). This scoring system utilizes only three objective parameters, the serum bilirubin, INR, and creatinine. Using these variables, a MELD score is determined, ranging from 7 to 40, and this has been found to correlate with 3-month mortality without transplantation. Currently, patients are generally not considered for liver transplantation on the basis of chronic liver disease until their MELD score reaches 15.

Chronic Hepatitis C

Chronic hepatitis C infection is one of the most common indications for liver transplantation today. Hepatitis C was previously categorized under the heading non-A, non-B hepatitis, but molecular techniques allowed the identification of this single-stranded RNA virus in 1989. Although it was a common cause of transfusion-associated hepatitis in the past, this risk is now <0.05% per unit of blood product transfused with the current testing of banked blood. Many patients with chronic hepatitis C have such identifiable risk factors as previous drug use, previous transfusions, and multiple sexual partners, but up to 50% have no definable risk factors. Its course is usually slowly progressive, and most patients have chronic infection for 10 to 20 years before complications of liver disease occur or a liver transplant is needed. Only approximately 20% of patients clear the hepatitis C virus in response to acute infection. Fortunately, hepatitis C has become a curable disease because of recent advancements in treatment. The new treatments remain costly, however, and patients with

advanced disease and at a high risk of complications are prioritized for treatment.

After liver transplantation for chronic hepatitis C, reinfection of the transplanted liver is nearly universal, but fortunately, the course of hepatocellular injury is indolent in most patients. New strategies, including antiviral therapies, are under investigation, but no effective measures to prevent allograft infection have been established. Although the short-term results of liver transplantation for hepatitis C are satisfactory in most cases, there can be development of cirrhosis in the allograft leading to graft failure.

Chronic Hepatitis B

Chronic hepatitis B infection, unlike hepatitis C infection, shows a marked propensity to cause significant hepatocellular injury in the transplanted allograft if untreated, with a high incidence of early graft loss and death of the transplant recipient. Although at one time hepatitis B infection was a contraindication to liver transplantation, the use of hepatitis B immunoglobulin to suppress viral expression along with antiviral therapy (e.g., adefovir) has been very effective in preventing the recurrence of hepatitis B virus (HBV) in the posttransplant period in the majority of patients. Fortunately, the universal use of HBV vaccination in the United States has markedly reduced this as an indication for transplantation. Chronic hepatitis B infection is still endemic in many regions of the world and can be seen in immigrants to the United States.

Alcoholic Liver Disease

Transplantation for alcoholic liver disease is one of the most controversial indications for liver transplantation. With intensive pretransplant screening, including the completion of an alcohol rehabilitation program and a period of supervised abstinence (usually ≥ 6 months), the risk of recidivism is $<10\%$ to 15% . Of those who consume alcohol after transplantation, continued alcohol use to the point of causing liver disease in the allograft is extremely rare. For reasons that are not well understood, as many as one-third of patients with a history of alcohol abuse also have serologic markers for hepatitis C infection without other known risk factors.

Fulminant Hepatic Failure

Fulminant hepatic failure occurs when massive hepatocyte necrosis or severe impairment of liver function occurs. These patients do not have evidence of chronic liver disease. Common causes of fulminant hepatic failure include viral infection and hepatotoxic drugs (e.g., anesthetic drugs, acetaminophen, isoniazid). Mushroom poisoning occurs in certain areas of the United States (Pacific Northwest) and Europe, where wild mushrooms are gathered and eaten by unsuspecting individuals. Liver dysfunction occurs within 8 to 12 weeks of the onset of symptoms. In these patients, hepatic encephalopathy develops and can progress to coma, brain stem herniation, and death without liver replacement. The INR is usually significantly prolonged, and reversible renal insufficiency (HPS) may develop. Because these patients do not have chronic liver disease, muscle wasting and portal hypertension are usually not present. For this reason, liver transplantation is technically easier to perform than in the setting of chronic liver disease.

Most patients die within 1 to 2 weeks of presentation without liver transplantation, because of the rapidly advancing nature of liver dysfunction in this setting.

The rapid progression of fulminant hepatic failure necessitates an aggressive and accelerated workup in addition to aggressive supportive measures. Some patients with milder forms recover without liver

transplantation, but the period of observation cannot extend for too long or it may not be possible to obtain a suitable donor liver in time to perform a successful transplant. Thus, the decision to proceed with liver transplantation requires careful judgment by the treating physicians who must weigh the risks of death without a transplant against the potential commitment to lifelong immunosuppression in a patient who might otherwise recover without this procedure. Clinical trials with extracorporeal liver support systems are underway. These systems may prevent cerebral injury while the injured liver recovers or until a suitable donor liver is located. In the future, these systems may successfully assist patients during this critical period.

ANATOMY AND PHYSIOLOGY OF THE SPLEEN

The normal adult spleen weighs between 75 and 150 g and is the largest mass of lymphoid tissue in the body. As such, it plays a key role in maintaining the integrity of an individual's immune status. The spleen resides in the left upper quadrant of the abdomen, bounded by the left hemidiaphragm superiorly and the lower thoracic cage anterolaterally and posteriorly (Figure 20-15). The spleen is intimately associated with the tail of the pancreas, stomach, left kidney, colon, and diaphragm by a series of suspensory ligaments: the splenorenal, gastrosplenic, splenocolic, and splenophrenic ligaments.

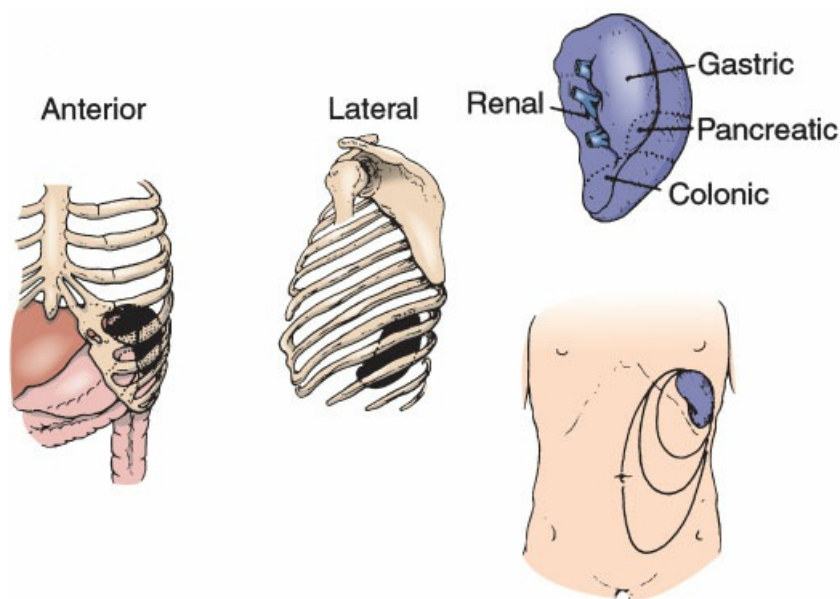

Figure 20-15 Normal external relations of the spleen. (Reprinted with permission from Mulholland MW, Lillemoe KD, Doherty GM, et al, eds. *Greenfield's Surgery*. 4th ed. Philadelphia, PA: Lippincott Williams & Wilkins; 2006:940.)

The spleen is an extremely vascular organ that receives approximately 5% of the cardiac output. The organ has a potential dual arterial blood supply. The splenic artery provides the primary inflow, but when the splenic artery is occluded, the short gastric arteries provide collateral flow from the left gastric artery (Figure 20-16A). The splenic artery is a branch of the celiac artery and courses along the superior border of the pancreas, cranially to the splenic vein. There are usually four to six short gastric arterial branches from the left gastroepiploic artery. Venous drainage of the spleen occurs through the splenic and short gastric veins. The splenic vein parallels the splenic artery and joins the superior mesenteric vein to form the portal vein (Figure

20-16B).

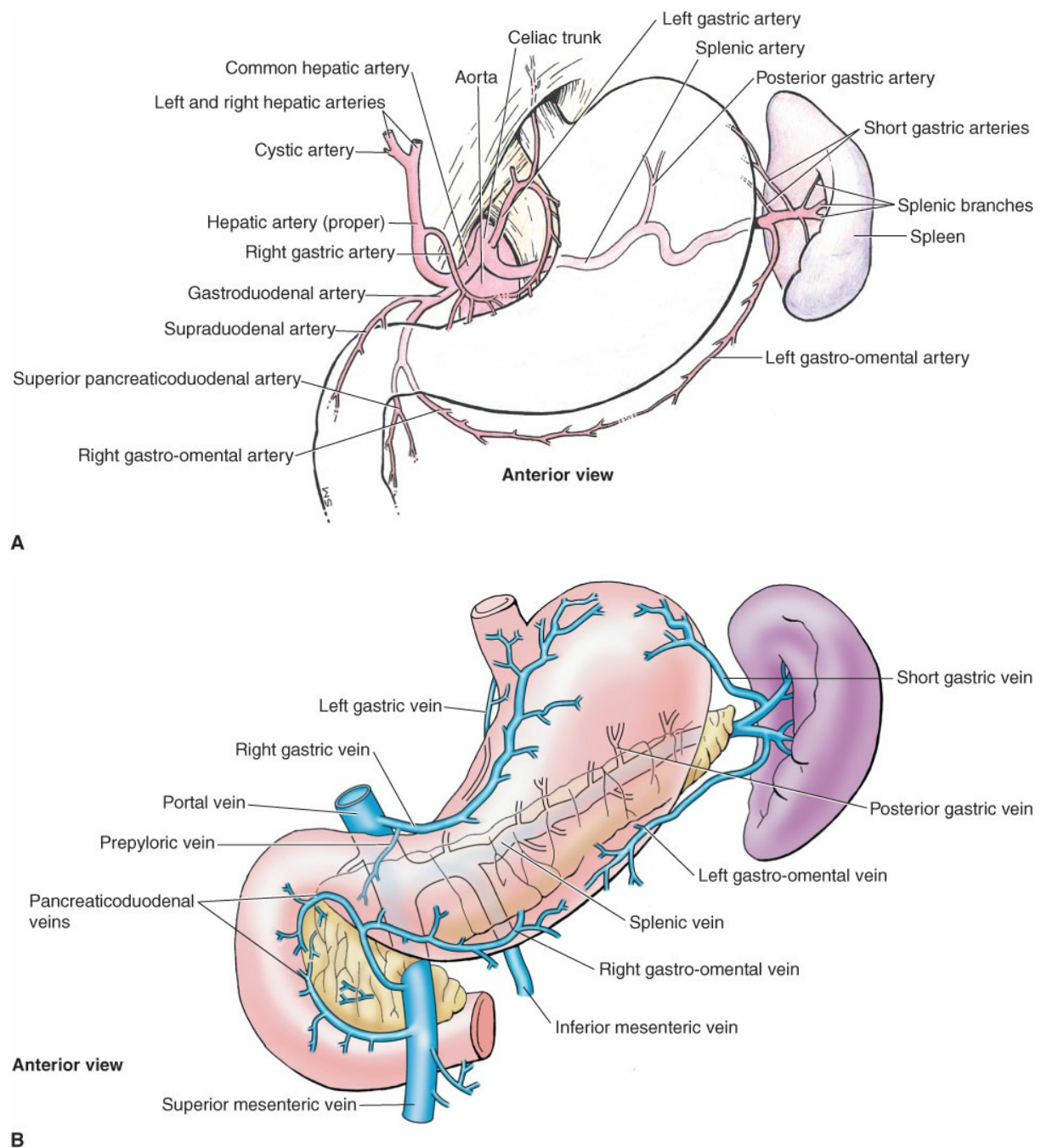

Figure 20-16 A, Arterial supply to the spleen. B, Venous supply to the spleen. (Reprinted with permission from Moore KL, Dailey AF, eds. *Clinically Oriented Anatomy*. 5th ed. Baltimore, MD: Lippincott Williams & Wilkins; 2005.)

A variety of developmental disorders affect the spleen. The most common developmental anomaly is the presence of accessory spleens in addition to a normal spleen. Accessory spleens are found in 10% to 30% of the population and are believed to result from a failure of separate splenic masses in the dorsal mesogastrium to fuse. The most common sites for accessory spleens, in order of decreasing frequency, are the splenic hilum, splenocolic ligament, gastrosplenic ligament, splenorenal ligament, and omentum (Figure 20-17). Failure to

identify and remove accessory spleens may lead to a relapse of various hematologic disorders after splenectomy.

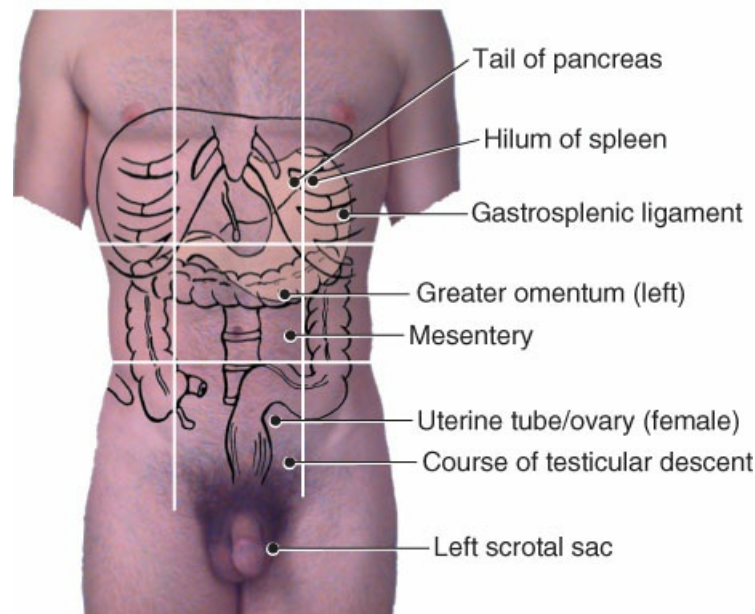

Figure 20-17 Potential sites of accessory spleens. The dots indicate where potential accessory spleens may be located. (Reprinted with permission from Moore KL, Dailey AF, eds. *Clinically Oriented Anatomy*. 5th ed. Baltimore, MD: Lippincott Williams & Wilkins; 2005.)

The spleen has several distinct functions, including hematopoiesis, blood filtering, and immune modulation. The function of the spleen is intimately related to its microstructure. Central to its microstructure is its microcirculation (Figure 20-18). A trabecular meshwork of fibrous tissue joins the fibroelastic capsule to the hilum of the spleen and surrounds the entering blood vessels. Blood enters the splenic parenchyma through central arteries that branch off the trabecular arteries. These central arteries course through the white pulp, where they are surrounded by periarterial lymphatic sheaths that consist primarily of T lymphocytes and macrophages that can process soluble antigens. Some blood flows into surrounding lymphatic follicles where B lymphocytes can proliferate in germinal centers. Mature antibody-producing cells (plasma cells) are found here. Blood that leaves the white pulp flows into a marginal zone, where it is directed either back to the white pulp or through terminal arterioles into the splenic cords of Billroth in the red pulp (open circulation). In the reticular network of the cords, which have no endothelial cells, blood percolates slowly and comes into contact with numerous macrophages before they enter the endothelial-lined sinuses that connect with the splenic vein branches. The red pulp is the site of removal of antibody-sensitized cells and particulate material. In some pathologic conditions, blood is shunted from the marginal zone directly into the sinuses (closed circulation) (depicted in the lower portion of Figure 20-18), bypassing much of the critical filtering function.

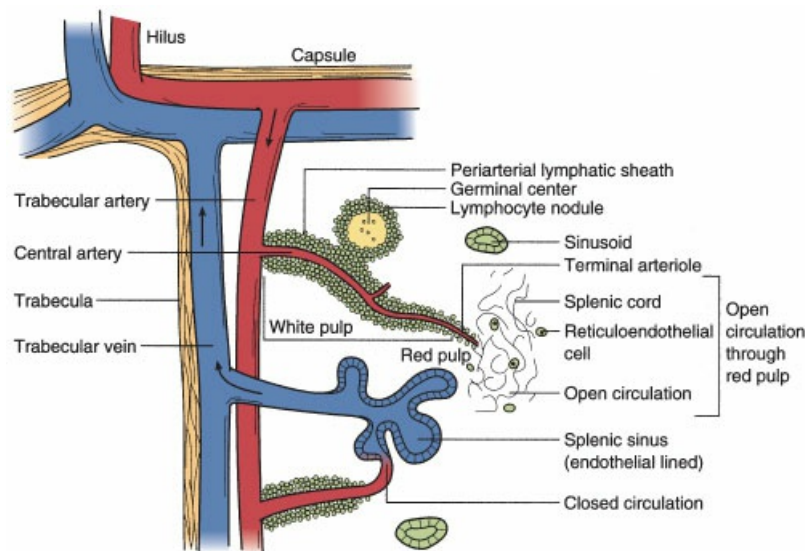

Figure 20-18 Microanatomy of the spleen, with its functional components, showing both open and closed circulations. (Reprinted with permission from Moore KL, Dailey AF, eds. *Clinically Oriented Anatomy*. 5th ed. Baltimore, MD: Lippincott Williams & Wilkins; 2005.)

The spleen's role in extramedullary hematopoiesis is found in the fetus, but this activity usually ceases by birth in normal humans. In its role as a blood filter, the spleen culls abnormal and aged erythrocytes, granulocytes, and platelets from the nearly 350 L/day of blood that passes through it. As red blood cells (RBCs) near the end of their lives (normal RBC lifespan, 110 to 120 days), they are removed in the red pulp because they lose membrane integrity and the ability to deform appropriately when entering the splenic sinuses. In addition, as normal RBCs deform to enter the splenic sinuses, "pitting" occurs, which removes nuclear remnants (Howell-Jolly bodies) and inclusions such as denatured hemoglobin (Heinz bodies) and iron (Pappenheimer bodies).

The role of the spleen in the sequestration and destruction of granulocytes and platelets under normal circumstances is not well understood. Normally, one-third of the body's platelets are stored in the spleen. Abnormal splenic processing of platelets occurs in several diseases and causes marked thrombocytopenia. Splenectomy is usually followed by transient thrombocytosis.

The spleen is part of the reticuloendothelial system and plays an important role in the immune system. It provides both nonspecific and specific immune responses. The spleen is the body's largest source of immunoglobulin M (IgM), and splenectomy causes a marked decrease in IgM and opsonin production. Because of its mass and its position in the circulation, the spleen probably plays a major role in modulating the systemic cytokine response to infection. However, little is understood about this role.

APPROACHING DISORDERS OF THE SPLEEN—GENERAL DIAGNOSTIC CONSIDERATIONS

History and Physical Examination

When evaluating a patient with a possible surgical disorder involving the spleen, it is important to obtain accurate and pertinent personal and family history. The physician should ask if the patient has a history of

easy or abnormal bleeding or bruising, including spontaneous nose bleeds, bleeding from the gums, or excessively heavy menstrual cycles. Careful evaluation of medications includes any medication that may interfere with platelet function. A personal or family history of any blood disorders, as well as lymphoma or leukemia, is also important to making the diagnosis. If the patient already has a specific diagnosis, it is important to note what treatments, if any, have already been attempted and if the patient had a successful response.

It is usually difficult to palpate a normal spleen. Palpation of the spleen is performed bimanually with the patient lying flat (Figure 20-19) or with Middleton's method (Figure 20-20).

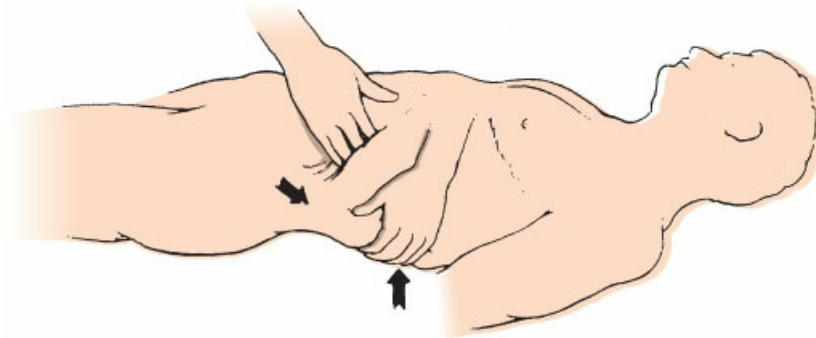

Figure 20-19 Bimanual palpation of the spleen.

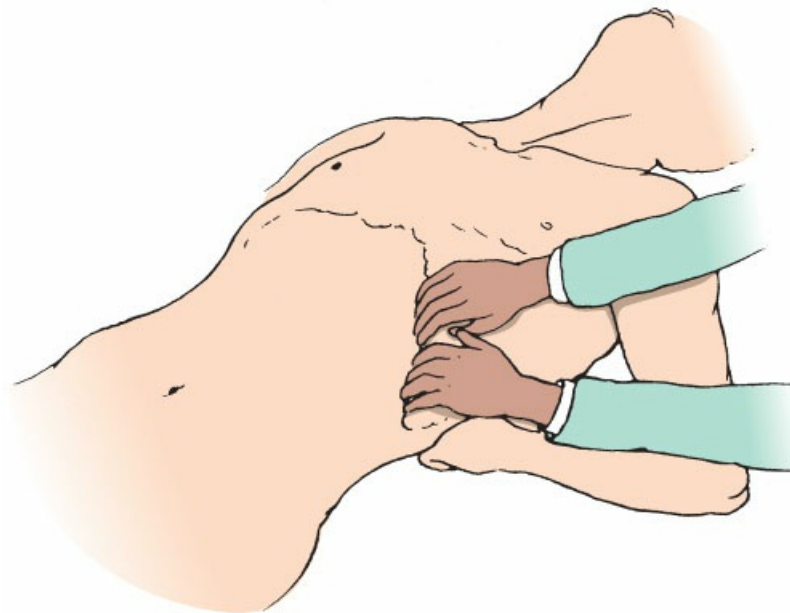

Figure 20-20 Palpation of the spleen with Middleton's method.

A spleen that is enlarged secondary to a hematologic condition is usually not tender. Therefore, discomfort on palpation alerts the clinician to the possibility of splenic infection, splenic infarction, or splenic rupture.

Radiographic Imaging

A variety of radiographic techniques are available to aid in the diagnosis and treatment of disorders of the

spleen.

Plain Abdominal Roentgenogram

Plain films of the abdomen rarely show the normal spleen. However, splenomegaly is suggested when there is displacement of the colon inferiorly or the stomach medially, or when the left diaphragm is elevated. At times an enlarged splenic shadow is seen (Figure 20-21). Fractures of the lower left ribs suggest concomitant splenic rupture.



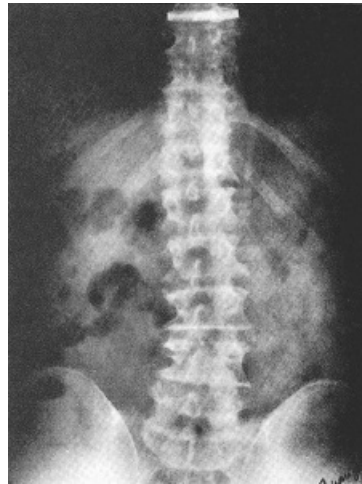

Figure 20-21 Plain film of the abdomen showing an enlarged spleen (radiopaque shadow in the left upper quadrant).

Ultrasound

Ultrasound is a useful tool for the evaluation of splenic size. Sonography may show splenomegaly, splenic cysts, or splenic abscesses (Figure 20-22). Abdominal ultrasound is one of the best ways to rapidly evaluate trauma patients for the presence of blood within the abdomen (see discussion in the abdominal trauma section of Chapter 9). However, gas within the intestines may interfere with visualization of the spleen and other abdominal structures. Sonography and Doppler imaging can be used to obtain information about the patency of splenic vessels.

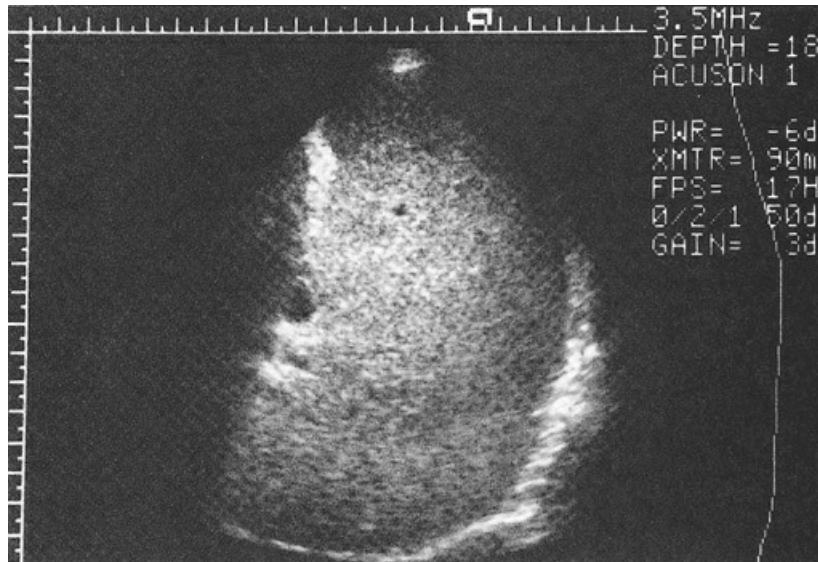

Figure 20-22 Ultrasound of the left upper quadrant showing an enlarged spleen. In this case, splenomegaly is secondary to myelofibrosis.

Computed Tomography

CT scanning done with intravenous and oral contrast agents is the most useful imaging technique to determine splenic size and detect splenic injury (Figure 20-23). CT scans also provide useful information about other potential disease processes or injuries in adjacent organs. Splenic cysts and abscesses are clearly shown by CT scans, and percutaneous drainage can be performed under CT guidance. CT scans can be used to follow splenic injuries and to obtain information about the patency of splenic vessels, but sonography is preferred, as it does not require radiation of the patient.

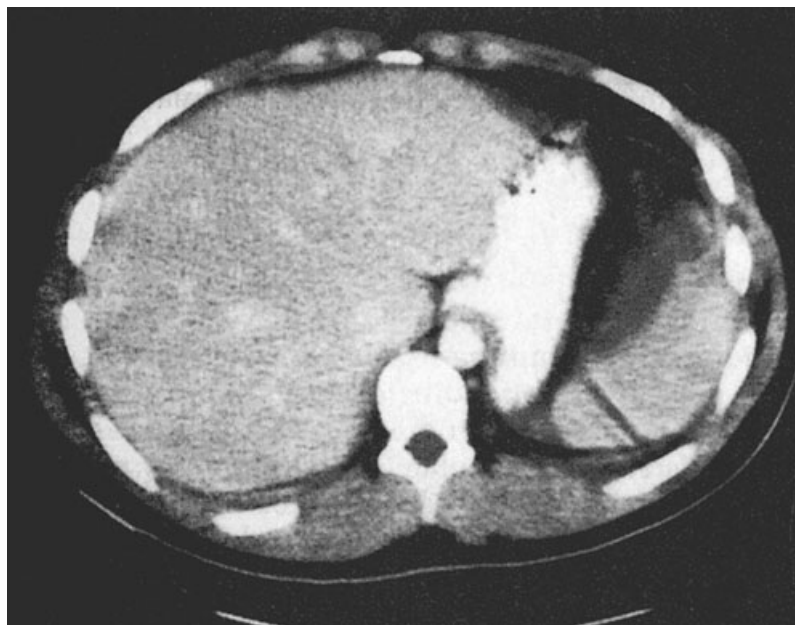

Figure 20-23 Computed tomography scan of the abdomen showing a subcapsular hematoma of the spleen.

Radionuclide Scans

Colloid suspensions of technetium are taken up by the reticuloendothelial system, and subsequent imaging gives information about splenic size and function. Radionuclide scans are helpful in searching for missed accessory spleens in cases in which splenectomy failed to control the underlying hematologic disorder, or in cases with a later return of the hematologic disorder after a period of improvement. Radionuclide scans can also help differentiate an accessory spleen from a tumor in the tail of the pancreas. Splenosis results in uptake in aberrant positions.

Angiography

Thin-slice rapid CT angiography has replaced splenic artery catheterization for evaluation of the spleen in stable patients after sonography shows intraabdominal fluid in cases of trauma. CT angiography is also useful in showing splenic vein thrombosis and aids in planning portal venous decompressive procedures. Angiography is also helpful in the evaluation of splenic tumors. Splenic artery embolization may be a useful adjunct to lessen bleeding in patients undergoing elective laparoscopic or open splenectomy. Partial splenic embolization is used to control hypersplenism in children with portal hypertension and to control bleeding in patients with splenic injuries.

SURGICAL DISORDERS OF THE SPLEEN

The spleen is subject to a variety of disorders that may require surgical intervention (see Table 20-5). Trauma is the most common reason for splenectomy. Alternatives to total splenectomy (e.g., partial splenectomy, embolization to control bleeding, and, image-guided percutaneous drainage procedures) are often used successfully.

TABLE 20-5 Indications for Splenectomy

Splenic rupture (repair of the spleen is preferred in certain patients)
Trauma
Iatrogenic injury
Hematologic disorders
Hemolytic anemias
Hereditary spherocytosis
Hereditary elliptocytosis
Thalassemia minor and major (rarely)
Autoimmune hemolytic anemia not responsive to steroid therapy
Idiopathic thrombocytopenic purpura
Immunologic thrombocytopenia associated with chronic lymphocytic leukemia or systemic lupus erythematosus
Thrombotic thrombocytopenic purpura (rarely)
Hypersplenism associated with other diseases
Inflammation

Infiltrative diseases
Congestion
Leukemia and lymphoma (rarely)
Other diseases
Splenic abscess (often associated with drug abuse or AIDS)
Primary and metastatic tumors
Splenic cysts
Splenic artery aneurysm
Bleeding gastric varices secondary to splenic vein thrombosis

Splenic Trauma

The spleen is the most commonly injured organ following blunt abdominal trauma and the second most commonly injured organ after penetrating abdominal trauma. Traditionally, injuries to the spleen were treated with prompt splenectomy. However, a recognition of overwhelming postsplenectomy infection (OPSI), coupled with a better understanding of the immunologic function of the spleen, has led to attempts at splenic preservation in the hemodynamically stable patient when feasible. In unstable patients with ruptured spleens, expeditious splenectomy remains the standard of care. See Chapter 9.

Disorders of Splenic Function

Disorders of the splenic function are classified as either functional or anatomic. Functional disorders are considered in terms of too little function (hyposplenism and asplenia) or excessive function (hypersplenism). Congenital asplenia or hyposplenism is extremely rare. Splenectomy is the most common reason for the asplenic state, although other conditions (e.g., sickle cell anemia) may lead to a functional asplenic state. The size of the spleen is not related to its hematologic function. Splenomegaly (anatomic enlargement of the spleen) is caused by a variety of conditions (Table 20-6) and should not be confused with hypersplenism (excessive function of the spleen).

TABLE 20-6 Classification of Splenomegaly (Based on Degree of Enlargement)

Slight	Moderate	Great
Chronic passive congestion	Rickets	Chronic myelocytic leukemia
Acute malaria	Hepatitis	Myelofibrosis
Typhoid fever	Hepatic cirrhosis	Gaucher's disease
Subacute bacterial endocarditis	Lymphoma (leukemia)	Niemann-Pick disease
Acute and subacute infection	Infectious mononucleosis	Thalassemia major
Systemic lupus erythematosus	Pernicious anemia	Chronic malaria
Thalassemia minor	Abscesses, infarcts	Leishmaniasis
	Amyloidosis	Splenic vein thrombosis

There are three categories of disorders of splenic function for which splenectomy may be helpful: hemolytic anemias, immune thrombocytopenia (ITP), and cytopenia associated with splenomegaly from other diseases (secondary hypersplenism).

Hemolytic Anemia

Hemolytic anemia may be hereditary or acquired. Hereditary hemolytic anemias are classified into three broad areas: membrane structural abnormalities, metabolic abnormalities, and hemoglobinopathies (Table 20-7).

TABLE 20-7 Hereditary Hemolytic Anemias

Type	Inheritance	Defect	Usefulness of Splenectomy
Abnormal Membrane Structure			
Spherocytosis	Autosomal dominant	Deficiency in spectrin (membrane component essential for deformability)	Usually
		Rigid erythrocytes cannot pass through splenic vasculature and are sequestered, leading to progressive splenomegaly	Usually
Elliptocytosis	Autosomal dominant	Decreased levels of spectrin; relatively mild in most cases	Rarely
Pyropoikilocytosis	Autosomal recessive	Rare variant of spherocytosis	Usually
Xerocytosis	Autosomal dominant	Water loss leading to increased concentration of hemoglobin	Rarely
Hydrocytosis	Autosomal dominant	Abnormality in erythrocyte Na ⁺ /K ⁺ transport	Often
Metabolic Abnormalities			
Pyruvate kinase deficiency	Autosomal recessive	Decreased ATP generation leads to membrane destruction	Rarely
G6PD deficiency	Sex-linked recessive	Pentose phosphate shunt is blocked and membrane is injured by oxidation injury from certain drugs (e.g., sulfamethoxazole, ASA, phenacetin, nitrofurantoin)	Never
Hemoglobinopathies			
Sickle cell	Autosomal recessive (homozygous more severe)	Valine substitute for glutamic acid at position 6 of β -chain of HbA; rigid, sickle-shaped cells at low O ₂	Rarely
Thalassemias	Many varieties	Deficits in the synthesis of one or more subunits of Hb	Rarely

ASA, aminosalicic acid; ATP, adenosine triphosphate; G6PD, glucose-6-phosphate dehydrogenase; Hb, hemoglobin.

Hereditary spherocytosis, an autosomal dominant trait, is characterized by abnormally shaped, rigid red cells as a result of a deficiency in membrane proteins (spectrin, ankyrin, or band 3). Splenectomy is usually indicated because it allows red cells to survive and hematocrit to reach near-normal values postoperatively. An intraoperative search for accessory spleens is *integral* to the procedure, because the remaining accessory spleens

can hypertrophy and reproduce the symptoms. Patients may present with symptomatic cholelithiasis, hemolytic episodes, or aplastic crisis. Because the risk of OPSI is much greater in young children, operation should be delayed until after 4 to 5 years of age.

Hemoglobinopathies (including sickle cell anemia, thalassemias), which are abnormalities in hemoglobin structure, can lead to red cell deformity and subsequent hemolytic anemia. Sickle cell disease is an autosomal recessive disease. The disease is manifest in a mild form in the heterozygous state and is more severe in the homozygous state. In homozygous sickle cell anemia, patients become functionally asplenic because of repeated splenic infarcts and fibrosis. Rarely, splenectomy is indicated in sickle cell patients with splenomegaly in hemolytic crisis. This treatment is usually confined to those treated early in the disease but is rarely required. Partial splenectomy has shown some efficacy in children in ameliorating the frequency and severity of hemolytic crises while preserving some of the spleen's immunologic function.

Thalassemias are characterized by deficits in the synthesis of one or more subunits of hemoglobin. There are many varied types. In thalassemia major (homozygous β -thalassemia), splenectomy is beneficial in reducing the requirements for transfusion, the physical discomfort from massive splenomegaly, and the potential for rupture. In thalassemia minor (heterozygous β -thalassemia), splenectomy can reduce the need for transfusion and the problems associated with iron overload. In general, patients who have thalassemia and undergo splenectomy are at the highest risk for OPSI. For this reason, alternatives to total splenectomy (e.g., splenic embolization, partial splenectomy) are preferred in these patients.

Acquired autoimmune hemolytic anemias are caused by exposure to chemicals, drugs, infectious agents, inflammatory processes, or malignancies. In many cases, a cause is not readily identified. RBCs from patients with autoimmune hemolytic anemias are coated with immunoglobulin, complement, or both, which results in a positive direct Coombs test. Patients with Coombs-positive hemolytic anemia should receive corticosteroid therapy and treatment for any underlying disorders. Splenectomy is indicated when steroids are ineffective or the patient has side effects during treatment. Coombs-negative hemolytic anemia is usually secondary to drugs, toxins, or infectious agents, and is best treated by removing the responsible agent. Further, anemias associated with warm reactive antibodies (usually IgG) do not include complement activation (CN1) and usually respond to splenectomy, whereas hemolytic anemias associated with cold reactive antibodies (usually IgM) are characterized by complement binding and agglutination and do not respond to splenectomy.

Thrombocytopenia

Thrombocytopenia has a variety of causes (Table 20-8). These platelet disorders are usually characterized by the coexistence of a low platelet count, a normal or increased number of megakaryocytes in the bone marrow, and the absence of other hematologic disorders or splenomegaly. The medication history is important, particularly the history of the use of drugs that interfere with platelet function (e.g., aspirin) or other therapeutic agents that are known to cause thrombocytopenia. Of these disorders, splenectomy is most often performed in idiopathic, immune-mediated thrombocytopenias (those in which a cause cannot be found). Splenectomy may also sometimes be indicated for other causes of thrombocytopenia such as idiopathic thrombocytopenic purpura, chronic lymphocytic leukemia, and systemic lupus erythematosus. Splenectomy is generally not indicated for drug-induced thrombocytopenia, neonatal thrombocytopenia, or post-transfusion purpura.

TABLE 20-8 Classification of Thrombocytopenia

Decreased production
Hypoproliferation (toxic agents, sepsis, radiation, myelofibrosis, tumor involvement of marrow)
Ineffective platelet production (megaloblastic anemia, Guglielmo's syndrome)
Splenic sequestration (congestive splenomegaly, myeloid metaplasia, lymphoma, Gaucher's disease)
Dilutional loss (after massive transfusion)
Abnormal destruction
Consumption (disseminated intravascular coagulation)
Immune mechanisms

Patients with thrombocytopenia often have multiple petechiae (pinpoint lesions that result from a breakage of small capillaries or increased permeability of the arterioles, capillaries, or venules). A confluence of petechiae results in purpura. Ecchymoses are extensive purpuric lesions and sometimes such hemorrhages spread along fascial planes. Ecchymoses are more suggestive of a coagulation disorder than of thrombocytopenia.

If the platelet count is low and coagulation disorders were ruled out by appropriate laboratory tests, then all medications should be discontinued. Antiplatelet antibodies are found in 85% of patients with ITP. The bone marrow is evaluated to determine whether the thrombocytopenia is the result of decreased production of platelets by assessing the number of megakaryocytes. In disorders of platelet destruction (e.g., ITP), the bone marrow shows either normal or increased numbers of megakaryocytes.

Immune Thrombocytopenia

Formerly known as idiopathic thrombocytopenic purpura, immune thrombocytopenia (ITP) is an acquired disease typified by the immune destruction of platelets. Primary ITP is associated with antiplatelet antibodies or T-cell-mediated platelet destruction, and many patients also have impaired platelet production. Secondary ITP is associated with other autoimmune disorders or viral illness such as HIV.

Most adult patients have primary ITP in the chronic form (duration >12 months), whereas ITP in children is most often self-limited. Among younger adults, chronic primary ITP is more common among females, but there is equal sex distribution in patients over 60 years of age. The diagnosis of ITP is made by history and physical exam along with inspection of the peripheral blood smear. It is notable that the majority of pediatric and adult patients do not have purpura at presentation. A course of corticosteroids remains the first-line treatment for ITP, although there is some variability in regard to standard prednisone versus high-dose dexamethasone with or without rituximab or thrombopoietin receptor agonists. The therapy for ITP continues to evolve, with decreasing incidence of splenectomy as a second-line therapy with the recent demonstrated efficacy of thrombopoietin receptor agonists.

Of patients who undergo splenectomy, long-term response rates are favorable, with 60% to 85% requiring no further therapy. HIV-positive patients and those with AIDS and symptomatic HIV-associated thrombocytopenia that is resistant to medical therapy appear to benefit from splenectomy with a sustained

resolution of thrombocytopenia in 60% to 80%. Splenectomy does not appear to accelerate the conversion rate to AIDS in HIV-positive patients.

Minimally invasive approaches to splenectomy, such as laparoscopic resection, have reduced the morbidity of this treatment. If platelet counts are <20,000, platelets should be available for transfusion during the procedure. Transfusion of platelets should not be performed before the splenic artery is clamped because transfused platelets are rapidly destroyed in the spleen. Recurrence of ITP may be related to persistent splenic tissue after splenectomy, either as overlooked accessory spleens or as splenosis in cases in which there is residual splenic tissue from splenic capsule rupture.

Thrombotic Thrombocytopenic Purpura

Thrombotic thrombocytopenic purpura (TTP) is a congenital or acquired disease of the arteries or capillaries. Acquired TTP is associated with autoimmune disease, medications, and infections. This microangiopathy is characterized by thrombotic episodes and low platelet counts. The classic pentad of clinical features consists of fever, purpura, hemolytic anemia, neurologic manifestations with changes in mental status, and renal disease. The complete pentad is not universally seen at presentation and the presumptive diagnosis is sufficiently made by the presence of microangiopathic anemia and thrombocytopenia. Mortality from untreated TTP is approximately 90%. Congenital TTP is treated with prophylactic plasma infusion. Plasmapheresis, a therapy aimed at removing plasma-derived factors that cause platelet aggregation, is usually successful, either alone or in combination with antiplatelet therapy, whole-blood exchange transfusions, and steroids. Splenectomy may be used if these measures fail.

Hypersplenism Associated with Other Diseases

Hypersplenism is characterized by cytopenia (anemia, leukopenia, and thrombocytopenia, alone or in combination), normal or hyperplastic cellular precursors in the bone marrow, and correction of cytopenia observed after splenectomy. Splenomegaly may or may not be present and is not part of the diagnosis. A number of clinical syndromes are characterized by the destruction of various formed elements of the blood. Both infiltrative and congestive forms of splenomegaly are associated with hypersplenism (Table 20-9).

TABLE 20-9 Diseases Associated with Hypersplenism

Congestive diseases of the spleen
Portal hypertension
Splenic vein thrombosis
Infiltrative diseases of the spleen
Benign conditions (Gaucher's disease, Niemann-Pick disease, amyloidosis, extramedullary hematopoiesis)
Neoplastic conditions (leukemias, lymphoma, Hodgkin's disease, primary tumors, metastatic tumors, myeloid metaplasia)
Miscellaneous diseases
Felty's syndrome (rheumatoid arthritis, splenomegaly, neutropenia)
Porphyria erythropoietica

Cytopenia results from an increased sequestration of the cells in the spleen, increased destruction of cells by the spleen, or the production of antibodies in the spleen, leading to increased sequestration and destruction of cells. Peripheral blood smears may show pancytopenia, isolated thrombocytopenia, anemia, or leukopenia. Most cases of hypersplenism, however, show pancytopenia. The bone marrow is usually hyperplastic. In myelofibrosis, bone marrow examination shows an increased deposition of collagen.

In patients with splenomegaly, sequestration of both red cells and platelets occurs. Red cell transit time through the spleen increases proportionately with splenomegaly. Platelet survival is not usually affected; however, platelet sequestration by the enlarged spleen is increased. For this reason, thrombocytopenia usually develops before anemia in patients with hypersplenism associated with splenomegaly. The diagnostic approach is dictated by the accompanying features (e.g., hematologic findings, lymphadenopathy, portal hypertension, liver dysfunction, systemic infection).

Splenectomy is indicated for hypersplenism if the platelet count is $<50,000$, with evidence of bleeding; if the neutrophil count is $<2,000$, with or without frequent intercurrent infections; or if the patient has anemia requiring blood transfusion. With secondary hypersplenism, the underlying disease should be treated prior to the consideration of splenectomy. In myelofibrosis with myeloid metaplasia as well as other cases of extramedullary hematopoiesis, splenectomy is indicated only when the clinical evidence suggests that the compensatory hematopoietic function of the enlarged spleen is outweighed by accelerated sequestration and destruction of red cells. In benign cases of infiltrative splenomegaly (e.g., Gaucher's disease, an autosomal recessive disorder that causes an abnormal accumulation of glucocerebrosides in the reticuloendothelial cells), partial splenectomy and splenic embolization are used instead of splenectomy to treat hypersplenism and abdominal discomfort caused by massive splenomegaly. The application of partial splenic artery embolization has been limited by potential serious complications of infarction and abscess. In Felty's syndrome, a rare disorder associated with rheumatoid arthritis, leg ulcers or other chronic infections, splenomegaly, and neutropenia, splenectomy is controversial because the response is unpredictable. Splenectomy is usually performed for Felty's syndrome when severe recurrent infections or intractable leg ulcers occur. Hypersplenism associated with congestive splenomegaly as a result of liver failure and the vascular consequences of portal hypertension requires treatment of the hypertension rather than splenectomy. External radiation has been utilized in small series of patients with liver cirrhosis, splenomegaly, and hypersplenism with improvement in pain and cytopenia.

In most cases of secondary hypersplenism, splenectomy does not completely alleviate the cytopenia. Postoperatively, however, a dramatic increase in the number of platelets may occur and may be associated with thrombosis and thromboembolism, particularly in patients with myelofibrosis. Splenic and portal vein thrombosis as well as the more common deep vein thrombosis in the lower extremity veins may develop, especially if there is postoperative thrombocytosis. Close postoperative monitoring of platelets is essential with the initiation of antiplatelet therapy if needed. Hydroxyurea is the treatment of choice when there is significant postsplenectomy thrombocytosis.

Hematologic Malignancies

Although splenectomy is not indicated for acute leukemia, it has been used for some cases of chronic leukemia. In the recent past, splenectomy was believed to be an important therapeutic intervention early in the treatment of hairy-cell leukemia, an indolent, progressive form of chronic leukemia. Splenectomy is now reserved primarily for palliating cytopenias and symptoms of splenomegaly, whereas α -interferon and 21-deoxycoformycin are used as first-line treatments. Although historically used frequently, splenectomy as part of a staging laparotomy is now rarely performed for Hodgkin's disease because of improvements in imaging technologies and changes to better systemic forms of therapy. Splenectomy for non-Hodgkin's lymphoma is rarely indicated, except in patients with primary splenic lymphoma or symptomatic massive splenomegaly or hypersplenism.

CONSEQUENCES AND COMPLICATIONS OF SPLENECTOMY

Hematologic Changes

In a normal patient, after the spleen is removed, the WBC count increases by an average of 50% over baseline. In some cases, the number of neutrophils increases to 15,000 to 20,000 per mm^3 in the initial postoperative period. The WBC count usually returns to normal within 5 to 7 days. Elevation beyond this period suggests infection. In some patients, the elevation of the white count is permanent. In such cases, there is a normal differential count.

The peripheral smear of a patient who has undergone splenectomy routinely shows Howell-Jolly bodies (nuclear remnants), nucleated red cells, Heinz bodies (hemoglobin precipitates), Pappenheimer bodies, and pitted red cells on phase microscopy. Some RBCs may show abnormal morphology. The absence of these findings after splenectomy for hematologic disease suggests that an accessory spleen was missed. A radionuclide spleen scan may be useful for identifying retained splenic elements. The platelet count increases by 30% between 2 and 10 days after splenectomy and usually returns to normal within 2 weeks. Thrombocytosis (platelet count $>400,000/\text{mm}^3$) occurs in as many as 50% of patients. Theoretically, this increase predisposes the patient to thrombotic complications (e.g., deep vein thrombosis in the lower extremities, thrombosis of the mesenteric veins, and possible pulmonary embolism). However, little evidence supports a correlation between absolute platelet count and thrombosis. Most thromboses and pulmonary emboli occur in patients who have myeloproliferative disorders. Postoperative therapy with platelet inhibitors (e.g., aspirin, dipyridamole) has been used in patients who have myeloproliferative disease and platelet counts $>400,000/\text{mm}^3$ and in all other patients after splenectomy if the platelet count is $>750,000/\text{mm}^3$. Treatment continues until the platelet count returns to normal. Anticoagulation with heparin or warfarin therapy is not beneficial and should be avoided. For more extreme elevations of the platelet count, treatment with hydroxyurea is indicated.

Immune Consequences

The risk of OPSI varies with the age of the patient at the time of splenectomy and the reason for splenectomy. In otherwise normal children, the potential risk of OPSI is approximately 2% to 4%. In adults, it is approximately 1% to 2%. Patients who undergo splenectomy for hematologic disorders are at the highest risk. The overall incidence of OPSI in postsplenectomy patients is 40 times that of the general population.

OPSI usually does not occur in the immediate postoperative period. Residual functioning splenic tissue may lessen the risk as evidenced by the lower incidence of postsplenectomy sepsis in trauma patients in whom retained accessory spleens and the development of splenosis are likely to account for some residual immune protection.

Overwhelming infections are usually caused by encapsulated organisms. *Streptococcus pneumoniae* (pneumococcus) is the most common agent (75%), followed in decreasing frequency by *Haemophilus influenzae*, *Neisseria meningitidis*, β -hemolytic streptococcus, *Staphylococcus aureus*, *Escherichia coli*, and *Pseudomonas*. Viral infections, most commonly herpes zoster, may be severe in splenectomized patients. Some parasitic infections (babesiosis, malaria) also overwhelm the splenectomized host. Overwhelming infections with encapsulated bacteria (e.g., pneumococcus) are insidious in onset, often mimicking a cold or flu. However, within a few hours, patients may become septic, and death may ensue rapidly (24 to 48 hours) despite vigorous antibiotic therapy. Adrenal infarction causing adrenal insufficiency is often associated with these infections (Waterhouse-Friderichsen syndrome).

Polyvalent pneumococcal polysaccharide vaccines are given after total splenectomy or conservative splenic operation for trauma. Patients with splenic trauma who are managed nonoperatively are also vaccinated. Neither the surgeon nor the patient should consider this vaccine full protection against overwhelming postsplenectomy sepsis. Both clinical and experimental evidence suggests that splenectomized patients may not respond well to pneumococcal polysaccharide antigens. Children who are younger than 2 years of age also do not become effectively immunized. In addition, pneumococcal types that are not contained in the vaccine (or other bacteria) may cause overwhelming sepsis. Patients who undergo elective splenectomy should be immunized well in advance of surgery. The exact timing for immunization is unknown, but longer than 1 week before surgery is probably sufficient. However, if the patient undergoing splenectomy is being treated with steroids, this may lessen the immune response. In such patients, delayed immunization after steroids have been discontinued may be preferred. Additionally, it is wise to wait until the patient is nutritionally intact and recovers from other injuries before administering vaccinations. Vaccinations against *H. influenzae* type B and *N. meningitidis* are available and should be considered for asplenic patients. Pneumococcal conjugate vaccines are now available and recommended for children; however, their efficacy after splenectomy is not clearly defined.

Other Complications after Splenectomy

Morbidity and mortality rates after splenectomy are relatively low. Persistent hemorrhage after splenectomy occurs in <1% of cases, most commonly in patients who undergo splenectomy for thrombocytopenia. Pulmonary complications include atelectasis and left pleural effusion. Injury to the pancreas occurs in 1% to 5% of patients who undergo splenectomy. It may be clinically unrecognized and cause mild hyperamylasemia or may cause clinical pancreatitis, pancreatic fistula, or pancreatic pseudocysts. Gastric injury may lead to the development of a subphrenic abscess or gastrocutaneous fistula. Subphrenic abscesses are usually apparent within 5 to 10 days after surgery. Signs include fever, left upper quadrant pain, left pleural effusion, prolonged atelectasis, pneumonia, and prolonged leukocytosis. Ultrasonography and CT scanning are useful for identifying abscesses. Once identified, they should be drained promptly either percutaneously with image guidance or operatively.

SUGGESTED READINGS

- Garcia-Tsao G, Abraldes JG, Berzigotti A, et al. Portal hypertensive bleeding in cirrhosis: risk stratification, diagnosis, and management: 2016 practice guidance by the American Association for the Study of Liver Diseases. *Hepatology*. 2017;65(1):310–335.
- Rodeghiero F. A critical appraisal of the evidence for the role of splenectomy in adults and children with ITP. *Br J Haematol*. 2018;181(2):183–195.
- Strasberg SM, Phillips C. Use and dissemination of the Brisbane 2000 nomenclature of liver anatomy and resections. *Ann Surg*. 2013;257(3):377–382.
- Tapper EB, Lok AS. Use of liver imaging and biopsy in clinical practice. *N Engl J Med*. 2017;377(8):756–768.

Sample Questions

Questions

Choose the best answer for each question.

1. A 42-year-old woman presents to the emergency department after a motor vehicle accident. She sustains only minor injuries and is discharged in stable condition, but is referred to your clinic for follow-up of a 3-cm mass in segment 6 of the liver found on CT scan in the emergency department. This mass was found to demonstrate progressive peripheral-to-central enhancement with a central hypodense region. She does not drink alcohol and does not have any history of hepatitis or cirrhosis. Her liver function tests are normal. She does not take oral contraceptive pills. She has no complaints at this time, including no pain, nausea, jaundice, or weight loss. What is your recommendation to this patient?
 - A. Percutaneous biopsy for pathologic evaluation and diagnosis
 - B. Surgical resection of this lesion
 - C. Repeat imaging (CT or MRI) in 6 to 12 months
 - D. Referral to oncologist for initiation of systemic chemotherapy
 - E. Microwave ablation of this lesion
2. A 60-year-old woman with chronic hepatitis C is brought to an acute care clinic by her family because of increasing confusion. Physical examination identifies jaundice, spider angiomas, and splenomegaly. Neurologic examination shows the patient to be lethargic; asterixis is present. Which of the following pharmacologic agents is most appropriate for the treatment of this condition?
 - A. Spironolactone
 - B. Lactulose
 - C. Somatostatin
 - D. Ammonia
 - E. Midodrine

3. A 46-year-old man presents to the emergency department with hematemesis. There have been no prior episodes. He admits to drinking a pint of hard liquor daily for more than 10 years. Upper GI endoscopy is performed and shows bleeding esophageal varices. Which of the following is the best management for this patient's bleeding?
- A. Emergency surgical portosystemic shunt
 - B. Luminal tamponade
 - C. Endoscopic rubber band ligation
 - D. TIPS
 - E. Peritoneovenous shunt
4. A 55-year-old man with known cirrhosis presents to the emergency department with severe abdominal pain. He appears ill. His blood pressure is 90/50 mm Hg, pulse is 110 beats/minute, respirations are 24/minute, and temperature is 38.8°C. The abdomen is distended and tender; a fluid wave is present. Blood test results are a Hgb of 13 g/dL, a WBC of 16,500/μL, normal electrolytes, a urea nitrogen of 10 mg/dL, and a creatinine of 1.1 mg/dL. A CT scan shows a small shrunken liver, an enlarged spleen, and a large volume of ascites. The ascites is sampled by paracentesis, and the results of this analysis are a WBC of 750 cells/mL with 90% neutrophils; cultures are positive for a single gram-negative aerobic organism. Which of the following is the most likely diagnosis?
- A. Perforated viscus
 - B. Carcinomatosis
 - C. Mallory-Weiss tear
 - D. SBP
 - E. HPS
5. For the patient in question 4, which of the following is the most appropriate immediate therapy?
- A. Exploratory laparotomy
 - B. Intraluminal antibiotics
 - C. Protein restriction
 - D. Intravenous antibiotics
 - E. Albumin

Answers and Explanations

1. Answer: C

The imaging characteristics of this lesion (progressive peripheral-to-central enhancement) and a lack of risk factors in this patient make a diagnosis of hemangioma most likely. These lesions are typically asymptomatic and remain benign. Biopsies should generally be avoided early in the workup of an asymptomatic patient and are often not necessary to determine the diagnosis. Surgical resection would not be necessary for this small asymptomatic hemangioma, whereas surgical resection can be considered in patients with symptomatic hemangiomas or giant cavernous hemangiomas. It is reasonable at this

stage to proceed with follow-up imaging to confirm the diagnosis and evaluate for any rapid change in growth. Microwave ablation or chemotherapy would not be indicated for treatment in this patient. For more information on this topic, please see the section on Hemangioma.

2. Answer: B

The answer is lactulose, a nonabsorbable disaccharide that acts to increase stool transit and convert ammonia to a nonabsorbable ammonium (NH_4^+). Increased levels of ammonia are associated with the development of hepatic encephalopathy, and therefore, additional ammonia administration would not be indicated. The goal of lactulose administration is for patients to have three to five soft stools per day. Spironolactone is a potassium-sparing diuretic used in patients with chronic liver disease and fluid retention (peripheral edema and ascites). Somatostatin is a GI peptide that regulates endocrine function, often used to decrease mesenteric blood flow in patients with portal hypertensive bleeding. Midodrine is a vasoactive antihypotensive oral peptide used in patients with symptomatic orthostatic hypotension. For more information on this topic, please see the section on Hepatic Encephalopathy.

3. Answer: C

Endoscopic therapy with rubber band ligation has become the procedure of choice in patients with bleeding esophageal varices and should be performed as soon as the diagnosis is made and the patient initially stabilized. Emergency surgical portosystemic shunt procedures are associated with a very high morbidity and mortality rate, especially liver failure. In addition, other measures are usually able to control bleeding so that invasive procedures can be performed on a semielective basis under optimized conditions. Luminal tamponade with a Sengstaken-Blakemore (or similar device) tube is usually employed as a last-ditch effort in patients who have failed medical management and endoscopic therapy. TIPS is associated with a high rate of liver failure when performed as an emergency procedure in unstable patients. For this reason, TIPS should be performed on an elective basis in patients with well-compensated liver disease. For more information on this topic, please see the section on Variceal Bleeding.

4. Answer: D

This patient has SBP. This is thought to occur in the setting of ascites with immunosuppression (cirrhosis) and is a marker of advanced, end-stage liver disease. Bacterial translocation across the gut is thought to be the leading cause in most cases. A perforated viscus is usually associated with free air on CT and plain films and will almost always show a polymicrobial infection on wound culture. In addition, the WBC count of the ascites in this setting would be much greater, typically higher than 10,000. Carcinomatosis can present with ascites, but this is usually gradual in onset and unassociated with severe pain. A Mallory-Weiss tear occurs following forceful vomiting and results in significant upper GI hemorrhage, with ascites not a typical finding. For more information on this topic, please see the section on Ascites.

5. Answer: D

In cases of SBP, culture of the ascitic fluid often shows a single organism but may not result in positive

growth, and clinical treatment decisions are made on an empiric basis, with antibiotic selection usually targeted toward enteric organisms. Exploratory laparotomy is never required for SBP, because the cause is bacterial contamination of the ascitic fluid, and this almost always resolves with appropriate antibiotic therapy. Intraluminal antibiotics (e.g., neomycin) are sometimes used for the treatment of hepatic encephalopathy, but because they are not absorbed from the GI tract, they are ineffective for the treatment of systemic infection. Protein restriction is sometimes required for the treatment of hepatic encephalopathy, but will have no effect on SBP. Intravenous albumin has been shown to be beneficial for the treatment of associated renal insufficiency in patients with cirrhosis and SBP. However, this therapy would be considered an adjunct in their management and not primary treatment of the SBP, per se. For more information on this topic, please see the section on Ascites.

Transplantation

Amy R. Evenson and Enjae Jung

Until the middle of the 20th century, the failure of any organ essential to life was uniformly fatal. However, technologies to sustain life despite transient organ failure were slowly developed. Two examples are early dialysis for acute renal failure and the refinement of respirators for respiratory insufficiency. The experimental techniques of organ and tissue transfer were attempted in humans, mostly in the form of kidney transplantation and skin grafting. Early attempts at kidney transplantation failed because the understanding of immunology did not evolve as rapidly as the surgical techniques for organ replacement. Now, because of improved understanding of immunology and the evolution of modern day organ and tissue preservation, end-stage failure of many organs essential to life no longer dooms the patient. In addition, tissues that are not vital to life (e.g., cornea, bone, skin, dura) can be transplanted, improving the quality of many lives.

ORGAN AND TISSUE DONATION

Organ transplantation can be a lifesaving therapy for many patients with organ failure. Organs and tissues for transplantation come from deceased or living donors. Although grafts from living donors have the advantages of increased graft survival and immediate graft function, deceased donors are the major sources of graft tissues. The organ donation and transplantation community in the United States continues to undergo dramatic and sustainable change for better performance and quality. Over the past 20 years, the number of transplanted organs from deceased donors has steadily increased, whereas transplants from living donors have plateaued (Figure 21-1) The sharp increase in deceased donation starting in 2013 has been attributed, at least in part, to the increased number of deaths from opioid overdose.

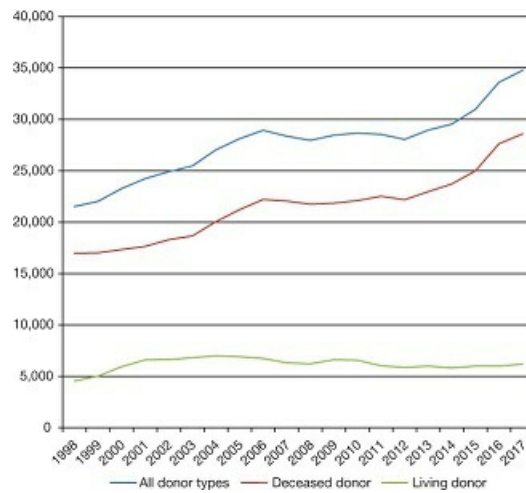

Figure 21-1 Total number of living and deceased donors of all organs recovered for transplant, 1998–2017. (From Hart A, Smith JM, Skeans MA. OPTN/SRTR 2016 Annual Report. *Am J Transplant*. 2018;18(S1):1–503.)

The total number of organs transplanted has increased by 61% over the past 20 years (Table 21-1). This rise is most notable for an almost 24-fold increase in the number of donations after cardiac death (DCD) and a three-fold increase in living liver donors. Both of these factors are reflective of the need to expand the donor pool to meet the demands of an increasing recipient waiting list. Vascularized composite allografts (i.e., face, arm, penis) and uterus transplantation are relatively new areas of organ transplantation, reflecting the expansion of organ transplant principles to new types of recipients in need. Increasingly, some living donors are not related to their intended recipients, and may not even know them, a practice known as nondirected or altruistic donation. All potential living donors undergo a thorough medical and psychosocial evaluation to ensure they are suitable candidates for donation. Transplant centers are also required to have an independent donor advocate to focus on donor well-being throughout the evaluation and transplant process.

TABLE 21-1 U.S. Transplants by Organ and Donor Type, 1998–2017

		1998	2017	Percentage Change (%)
All organs	Total	21,524	34,771	61
	Deceased	16,979	28,588	68
	Living	4,545	6,183	26
Kidney	Total	12,454	19,850	37
	Deceased	8,034	14,038	43
	Living	4,420	5,812	24
Pancreas	Total	245	213	–13
Kidney/pancreas	Total	972	789	–19
	Living	2	0	–
Liver	Total	4,519	8,082	79

	Deceased	4,427	7,715	74
	Living	92	367	299
Intestine	Total	70	109	56
	Deceased	68	108	59
	Living	2	1	-50
Heart	Total	2,348	1,043	-56
	Living	0	2	-
Heart/lung	Total	47	29	-38
Lung	Total	869	2,449	182
	Deceased	840	2,449	191
	Living	20	0	-
Vascularized composite allograft	Total	0	17 ^a	-
Uterus	Total	0	10 ^b	-
Donation after cardiac death	Total	189	4,685	2,379

OPTN/SRTR data as of May 15, 2018.

^aReflects entire U.S. experience through 2017 for craniofacial, scalp, penile, and bilateral or unilateral upper limb allografts.

^bReflects total U.S. experience through 2017 with four deceased donor and six living donor allografts.

The recognition of a potential deceased donor is the initial step in organ donation. Solid organs can be transplanted if they remain perfused *in situ* until the time of retrieval. Therefore, any patient who has been pronounced dead using brain death criteria is a potential donor. The diagnosis of brain death must be made before organ recovery is performed. The clinical neurologic examination remains the standard for the determination of brain death. The primary physician or a neurologic specialist usually makes this diagnosis. The President's Commission for the Study of Ethical Problems in Medicine and Biochemical and Behavioral Research defined brain death and endorsed criteria that are used as guidelines. These guidelines are separated into clinical criteria and confirmatory objective studies. Clinical criteria indicate that the individual is totally unresponsive to stimuli (Table 21-2). Clinical situations that mimic complete unresponsiveness (e.g., barbiturate or opiate overdose, profound hypothermia) must be excluded or corrected. Confirmatory studies support the diagnosis of brain death, but this diagnosis may be made by clinical criteria only. Evaluation of the potential donor requires serial observations over a period of 6 to 24 hours. During this time, referral by the primary hospital staff to the organ procurement organization is initiated.

TABLE 21-2 Criteria to Determine Cessation of Brain Function

Clinical Findings

In the absence of intoxications or sedative medication use, hypothermia, or acute metabolic derangement:

Absence of spontaneous respirations
Absence of pupillary light reflex
Absence of corneal reflex
Sustained apnea when disconnecting respirator
Confirmatory Tests
Cerebral angiography
Electroencephalography
Transcranial Doppler ultrasonography
Cerebral scintigraphy (technetium [^{99m} Tc] exametazime)

The most rapid increase in the rate of organ recovery from deceased persons has occurred in the category of donation after “cardiac death,” that is, a death declared on the basis of cardiopulmonary criteria (irreversible cessation of circulatory and respiratory function) rather than neurologic criteria used to declare “brain death” (irreversible loss of all functions of the entire brain, including the brain stem). The United Network for Organ Sharing (UNOS), a private nonprofit group based in Richmond, Virginia, operates the Organ Procurement and Transplantation Network (OPTN) under contract with the federal government and is committed to increasing the number of donors. OPTN/UNOS, as the networks are collectively known, have developed rules for donation after cardiac death. According to these rules, finalized in March 2007, the process begins with the selection of a suitable candidate and the consent of the legal next of kin to the withdrawal of care and retrieval of organs. Subsequently, life-sustaining measures are withdrawn under controlled circumstances in the intensive care unit (ICU) or the operating room; organ donation after an unexpected fatal cardiac arrest is rare. When the potential donor meets the criteria for cardiac death, a physician unconnected with the transplant team pronounces the patient dead. The time from the onset of asystole to the declaration of death is generally 5 minutes to ensure no spontaneous resumption of cardiac activity occurs. The organs most commonly recovered are the kidneys and liver; increasingly, the pancreas, lungs, and, in very rare cases, the heart are recovered. To avoid obvious conflicts of interest, neither the surgeon who recovers the organs nor any other personnel involved in transplantation can participate in end-of-life care or the declaration of death.

The outcomes for organs transplanted after cardiac death are similar to those for organs transplanted after brain death. However, the length of time varies as to which organs can be subjected to cessation of circulation until the initiation of perfusion with cold preservation solutions and still be transplanted successfully. It is best to retrieve the liver <30 minutes after the withdrawal of life-sustaining measures; the kidneys and pancreas may often be recovered up to 60 minutes after such withdrawal. Livers used after prolonged ischemic times are at increased risk for ischemic cholangiopathy as well as graft failure and death. If a patient does not die in a suitable time frame to permit organ recovery, end-of-life care continues and donation is canceled. This may happen in up to 20% of cases.

Eligible donors are previously healthy people who have sustained irreversible central nervous system injury as a result of trauma, cerebrovascular accident, central nervous system tumors, or cerebral anoxia. Contraindications to donation include organ-specific chronic medical problems, malignancy other than primary brain tumors, cardiac arrest that causes prolonged warm ischemia of organs, uncontrolled infection,

and HIV infection in most cases. Transplantation of livers (with normal biopsies) and kidneys from hepatitis B core (HBc) antibody-positive donors into recipients with appropriate serologic and viral profiles poses minimal risk of posttransplantation morbidity and mortality from viral transmission or disease. Similarly, organs (even livers with normal biopsies) can be recovered and transplanted from donors who are hepatitis C virus (HCV) antibody-positive. With the advent of direct-acting antiviral agents, use of hepatitis C-infected organs in nonhepatitis C-infected recipients is being evaluated in clinical trials. Clinical trials using organs from HIV-positive donors for recipients infected with HIV are in initial phases in the United States and have been used successfully in South Africa since 2008. The U.S. Public Health Service defines donors considered to be at increased risk of disease transmission on the basis of factors from their medical and social histories. Examples of such factors include men who have sex with men; nonmedical injection of drugs; people who have had sex in exchange for money or drugs; people who have had sex with a person known to have HIV, HBV, or HCV; people who have been incarcerated for more than 72 hours; patients for whom a medical or behavioral health history is unavailable or not obtainable; and patients involved in various other behaviors. Using data from national experience, the highest risk behavior (nonmedical injection of drugs) results in a disease transmission rate of 3 to 4 per 1,000 organs transplanted.

Potential recipients of deceased donor organs need to understand the risks of disease transmission and provide specific consent to receive these organs. The risk of disease transmission is generally considered to be lower than the risk of remaining on the transplant list until the next potential offer. All deceased donor kidneys are assigned a Kidney Donor Profile Index (KDPI) score that predicts the risk of failure on the basis of donor age, height, weight, race/ethnicity, history of hypertension or diabetes, cause of death, serum creatinine, HCV status, and whether the kidney is from a brain-dead donor or recovered after cardiac death. Kidneys with a KDPI score of over 85% have the worst predicted survival, require specific consent from potential recipients, and are used for patients who may not require a high-longevity kidney and would benefit from more rapid transplantation.

Age is a relative contraindication to donation. Acute or chronic diseases that affect certain organs may exclude them from consideration. Significant preexisting renal disease excludes kidney donation, and diabetes mellitus precludes pancreatic donation. Cardiac trauma, coronary artery disease, pneumonia, and advanced age exclude cardiac and heart-lung donation. Donors who are older than 35 to 40 years may require coronary catheterization to rule out significant cardiac disease. Pulmonary trauma, pneumonia, and respiratory compromise may preclude lung donation. Bronchoscopy may be required to rule out infection. Minimal hypertension may not be a contraindication to kidney donation, although severe hypertension is a general contraindication to cardiac or renal donation. Laboratory studies and biopsy are useful to determine the acceptability of donor organs (Table 21-3). Organs (even livers) from donors with a history of hepatitis B or hepatitis C may be used in selected cases where the recipient has antibody protection or is in life-threatening need of an organ transplant.

TABLE 21-3 Laboratory Studies Used to Determine Acceptability of Organs for Transplantation

Laboratory Study	Evaluated Organ
Blood, urine, sputum culture	All

Hepatitis screen, EBV, CMV, RPR	All
HIV	All
Blood group	All
BUN, creatinine	Kidney
Glucose, hemoglobin A1C	Pancreas
Liver function tests	Liver
Cardiac catheterization, echocardiogram	Heart, heart–lung
Electrocardiogram	Heart, heart–lung
Chest radiograph	Heart, heart–lung, lung
Creatinine phosphokinase, MB, troponin	Heart, heart–lung
Bronchoscopy	Lung

BUN, blood urea nitrogen; CMV, cytomegalovirus; EBV, Epstein-Barr virus; HIV, human immunodeficiency virus; MB, creatine kinase muscle/brain; RPR, rapid plasma reagin.

Consent for organ or tissue donation is obtained through a signed donor designation, driver's license designation, a consent statement, or a will. The U.S. system of organ donation relies on obtaining written consent for donation from next of kin in the absence of a signed donor designation or driver's license. If a medical examiner is involved, his or her permission may also be required. Public education efforts emphasize the fact that the optimal situation for organ donation occurs when the family has previously discussed and agreed on organ donation.

Donor Management

After the donor is declared brain dead, treatment is directed toward optimizing organ function. Ventilation is maintained with a mechanical respirator, and arterial blood gases are monitored. Because many patients who have closed head injuries are purposefully dehydrated to decrease cerebral edema, vigorous rehydration may be necessary. Donors who have massive diuresis because of diabetes insipidus may require vasopressin. If vigorous hydration with crystalloid or colloid is inadequate to maintain end organ perfusion, a vasopressor is used. Vasoconstrictors are avoided because of their vasospastic effect on the renal and splanchnic beds. Monitoring of cardiac and pulmonary function is imperative when a heart, heart–lung, or lung donation is considered. Severe hypernatremia (serum sodium over ~160 mEq/L) is a risk factor for liver nonfunction after transplant, so appropriate management with vasopressin and fluids is required. Bone, skin, dura, fascia, and cornea donors do not need a functioning cardiovascular system, and the corresponding tissue can be procured 12 to 24 hours after the cessation of cardiac and respiratory function.

Organ Preservation

Effective preservation of whole organs after recovery enhances the success of deceased donor transplantation by providing time for distant transplant centers to retrieve the needed organs, perform precise tissue typing and crossmatching between donor and recipient, prepare the recipient, and work with national and international organ sharing programs. The most critical steps in the preservation of solid organs are rapid

organ cooling and sterile storage in a cold environment.

The kidney, heart, lung, liver, and pancreas are routinely flushed *in situ* with a cold solution to stop metabolism rapidly. Usually, hyperosmotic (325 to 420 mOsm/L) or hyperkalemic solutions are used. In some situations, a colloid is added. The organs are subsequently removed, individually packaged in sterile containers, and placed in ice. Hypothermic (7°C to 10°C) continuous pulsatile machine perfusion with a colloid solution is used to extend renal preservation time. Pulsatile machine preservation is sometimes administered with an apparatus that includes a pulsatile pump, a membrane oxygenator, and tubing connected to the renal artery. Current research efforts include both normothermic and hypothermic machine perfusion systems for liver allografts to expand the pool of potential liver donors by improving the function of marginal organs and avoiding ischemia–reperfusion injury.

Organ and Tissue Allocation

After organs and tissues are recovered from a deceased donor, UNOS, the national allocation system, distributes the organs appropriately. All donors are registered with UNOS. As organs become available, the computer listing process matches the patients on the waiting list and the organs according to ABO compatibility. In addition, kidneys and kidney–pancreas combinations are distributed according to recipient factors, including age, prior transplantation, degree of sensitization to human leukocyte antigen (HLA), and waiting time. Hearts, livers, and lungs are shared primarily on the basis of ABO match and prioritized on the basis of recipient medical condition. In addition, the Model for End-Stage Liver Disease (MELD) score is used for liver allocation (see Chapter 20) with additional priority given for certain complications of liver disease, including early hepatocellular carcinoma, hepatopulmonary syndrome, acute liver failure, and other conditions. Allocation algorithms are updated periodically to optimize organ utilization while also balancing medical and ethical issues to share these scarce resources equitably. The transplant community and general public are encouraged to provide comments on pending changes to ensure transparency and the consideration of many perspectives during policy development.

IMMUNOLOGY

Transplantation involves a surgical procedure that transfers tissue from one site to another in the same individual or between different individuals. This tissue transfer can take a number of forms. An autograft is transplanted from one site of the body to another in the same individual (e.g., skin graft removed from the leg and placed on a wound elsewhere). An isograft is transferred between genetically identical individuals (e.g., renal transplant between monozygotic twins). An allograft is transplanted between genetically dissimilar individuals of the same species (e.g., deceased donor renal transplant). A xenograft is tissue that is transferred between different species (e.g., porcine skin grafted onto a human burn victim). An orthotopic graft involves placement of an organ in the normal anatomic position. An orthotopic graft usually necessitates removal of the native organ (e.g., cardiac or liver transplantation). A heterotopic graft involves placement of an organ at a site different from its normal anatomic position (e.g., kidney).

Components of the Immune System

The immune system is composed of cellular (T cells) and humoral (B cells/antibodies) components. T cells are derived from the thymus and play a central role in cellular immunity. They can be divided into CD4 and CD8 T cells and can recognize antigens presented by the major histocompatibility complex (also called HLA), through T-cell receptors (TCRs) expressed on their cell surface. B cells express a highly specialized form of antigen receptors, known as surface immunoglobulins, and are the precursors of plasma cells, which can secrete a soluble form of immunoglobulin, the antibody.

The highly polymorphic HLA loci are the primary targets of the alloimmune response. These genetic loci are located on the short arm of the sixth chromosome and are responsible for two classes of histocompatibility molecules. Class I antigens are single-chain glycoproteins and are cataloged as HLA, B, or C. These antigens are expressed on essentially all somatic cells and are recognized by CD8 T cells. Class II antigens are glycoproteins that have two polymeric chains, each with a common subunit. These antigens are present on B cells, dendritic cells, activated T cells, endothelial cells, and monocytes. Several series are found within this HLA locus, including the HLA-D locus and the HLA-Dr, Dq, and Dp loci. These class II HLA molecules are recognized by CD4 T cells.

The subloci are genetically transferred as haplotypes on a single segment of chromosome. Thus, a recipient shares one of two haplotypes with each parent. According to Mendelian genetics, a recipient has a 25% chance of sharing two haplotypes (called HLA identical), a 50% chance of sharing one haplotype, and a 25% chance of not sharing a haplotype with a sibling. Unrelated individuals randomly share similar antigens.

Antibodies may be present at birth (e.g., ABO blood group antibodies), or they may be acquired. Successful transplantation requires transplantation of ABO blood group-compatible organs. Unless transplantation occurs as part of a donor-incompatible protocol with recipient pretreatment, transplantation of incompatible organs that express ABO antigens (e.g., kidney, heart) results in antibody-mediated killing of the endothelium, leading to thrombosis and organ necrosis, a process known as hyperacute rejection. Donor-specific anti-HLA antibodies (DSAs) can be present in a patient before transplantation because of sensitization events, including previous transplant, blood transfusion, or pregnancy. The presence of pretransplant DSAs can predispose grafts to a higher risk of acute and chronic antibody-mediated rejection.

Crossmatch

Sera from prospective transplant recipients are routinely screened for the presence of preformed anti-HLA antibodies to determine the extent of alloimmunization. Traditionally, the screening is performed against a panel of cells, representing most antigens encountered in the general population. A complement-dependent cytotoxicity assay (CDC) is utilized. Lymphocytes from a panel of donors are mixed with the sera of the recipient, and complement is added to determine whether the recipient has antibodies that bind to the donor cells and thus activate complement. The results are reported as a percentage of panel cells that are killed by reacting with the anti-HLA antibodies in a patients' serum; hence the term *panel-reactive antibody* (PRA). The same technique has been used for crossmatching recipients against potential donors to determine their suitability. Newer techniques, including single-antigen bead testing, are used to identify the specific alloantibodies present in recipient blood. The single-antigen bead testing allows identification of all antibodies present in a recipient candidate and provides a measure of the intensity of the antibodies. This information can be used to determine whether a recipient candidate will have a positive crossmatch or increased risk of

rejection with specific HLA antigens and monitor the response to attempts to decrease the levels of these antibodies (i.e., desensitization).

The pretransplantation crossmatch test is the final immunologic screening step. Using the previously described HLA antibody screening assays, the potential donor's lymphocytes serve as the target cells for the patient's serum. There are two types of CDC crossmatch that depend on the type of donor lymphocytes that are used (T and B cells). A positive CDC crossmatch is generally a contraindication to transplantation. A more sensitive technique is the flow cytometry crossmatch, which can detect very low levels of circulating antibodies. Patient sera are incubated with donor lymphocytes and stained with fluorescence-labeled anti-CD3 (T-cell marker) and anti-CD19 (B-cell marker). Positive flow cytometry crossmatches have been associated with a higher rate of early acute rejection. If certain organs are transplanted in the presence of a positive crossmatch, circulating anti-HLA antibodies attach to the endothelium of the donor organ. The effects of circulating preformed antibodies may be neutralized with the use of plasmapheresis and infusion of IV immunoglobulin G (IgG). ABO matching and crossmatching are the most common tests performed before renal, cardiac, lung, and pancreas transplantation. ABO matching alone is performed for liver transplantation in most circumstances. Bone, skin, dura, and other cryopreserved or lyophilized tissues usually do not require ABO typing and crossmatching because their immunogenic activity is very weak after preservation.

Immunologic Events after Transplantation

Transplantation tolerance is defined as immune unresponsiveness to graft alloantigens in the absence of ongoing therapy, but not to other (third-party) antigens. The functional characteristics of tolerance are lack of demonstrable immune reactivity to donor graft alloantigens, presence of immune reactivity to other alloantigens, and absence of generalized immunosuppression for graft maintenance.

Rejection is an immunologic attempt to destroy foreign tissue after transplantation. It is a complex and incompletely understood event. Four types of clinically identified rejection occur. The forms of allograft rejection are classified according to the time of occurrence and the immune mechanism involved (Table 21-4).

TABLE 21-4 Rejection: General Pathology

Rejection Type	Time	Pathology	Treatment
Hyperacute	Immediately to hours	Swollen, edematous organ Antibody-mediated vascular thrombosis and necrosis Polymorphonuclear infiltrates	Usually prevented by crossmatching and blood group matching
Accelerated	2–5 d	Swollen, edematous organ Arterial necrosis Lymphocyte infiltration	No effective treatment
Acute	7–10 d; may recur during subsequent years	Mononuclear cell infiltration into vascular and interstitial spaces	Increased immunosuppression or change to different regimen
Chronic	Years	Obliterative vasculopathy Relentless deterioration	No effective treatment

Glomerular sclerosis, tubular atrophy, and interstitial fibrosis (kidney)
Myocardial fibrosis and coronary obliteration (heart)
Progressive bile duct loss (liver)
Bronchiectasis, pleural thickening (lung)

Hyperacute rejection occurs soon (minutes to several hours) after graft implantation. The organ becomes flaccid, cyanotic, and, in the case of the kidney, anuric. Histologically, polymorphonuclear leukocytes are packed in the pericapillary area, and endothelial necrosis with vascular thrombosis occurs. Hyperacute rejection is associated with preformed antibodies in the recipient directed toward either ABO blood group or HLA antigens. It rarely occurs today because of the practice of crossmatching and blood group matching.

Accelerated acute rejection occurs during the first several days after transplantation. In the kidney, it is characterized by oliguria and may be accompanied by disseminated intravascular coagulation, thrombocytopenia, and hemolysis. The organ becomes swollen, tender, and congested. Histologically, extensive arteriolar necrosis and perivasculitis are present. Monocyte/macrophage infiltration of renal allografts has been shown to adversely affect graft survival. Intense CD4 deposition in the glomerular basement membrane and peritubular capillaries can be found by immunofluorescence staining. This type of rejection is believed to represent an immunologic memory response to prior sensitization.

Usually, the antibody crossmatch is negative but may become positive after rejection occurs. A preformed antibody may be present at a low or undetectable level that produces a negative pretransplant crossmatch. This type of rejection is rare and difficult to control with current immunosuppressive regimens and may contribute to early graft loss. Even with the use of modern immunosuppressive therapy, acute rejection can occur in all deceased organ transplants. It may even occur in well-matched living related donor kidney transplants. Microscopically, T-cell infiltration occurs into vascular and interstitial spaces. The presence of dense clusters of B cells may be strongly associated with severe graft rejection, suggesting a pivotal role of infiltrating B cells in acute rejection. In the kidney, glomeruli are often spared relative to other regions. In the heart, the infiltrate is usually pericapillary and is associated with interstitial edema and myonecrosis. In the liver, the infiltrate is often seen in the area of the portal triad. In the lung, bronchiolitis occurs.

Acute rejection is treated with increased doses of immunosuppression. If it is reversed, the patient has an excellent chance of retaining the graft.

Chronic rejection is a slow, progressive process that occurs over a period of months to years. It is characterized by vascular intimal hyperplasia, lymphocytic infiltration, and atrophy and fibrosis of renal, cardiac, or hepatic tissue. Chronic rejection is mediated by both immune and nonimmune processes through poorly understood mechanisms. The healing process after repeated episodes of acute rejection, chronic graft injury by a delayed type of hypersensitivity response, chronic ischemia, antibody formation, calcineurin-inhibitor toxicity, and enhanced transforming growth factor (TGF)- β production have been proposed as alternative stimuli for the development of chronic allograft dysfunction. In the kidney, this injury is now described as *interstitial fibrosis with tubular atrophy* (IFTA).

Immunosuppressive Drug Therapy

Currently, nearly all recipients of allografts require immunosuppressive therapy. The sole exception is a patient who receives a transplanted organ from an identical monozygotic twin (isograft). Establishment of tolerance to transplanted organs and tissues is a major focus of transplant and immunology research. Because of their lack of lymphatic drainage, the eyes are an immune-privileged site. Thus, matching and systemic immunosuppression are rarely required for corneal transplants. However, when rejection occurs, topical steroids are used.

The role of immunosuppression is three-fold: (1) to provide induction immunosuppression at the time of transplantation, (2) to provide maintenance suppression of the immune system to prevent rejection, and (3) to treat episodes of rejection if the recipient “breaks through” the maintenance program. Immunosuppressive agents are classified as biologic or pharmacologic (Table 21-5). Many medications used in immunosuppression for organ transplantation are not approved by the Food and Drug Administration (FDA) for these indications and represent “off-label use.” Patients on long-term immunosuppression are at risk for skin cancers (both melanoma and nonmelanoma) and posttransplant lymphoproliferative disorder, a B-cell lymphoma commonly driven by Epstein-Barr virus infection or reactivation.

TABLE 21-5 Clinically Available Immunosuppressive Agents and Techniques in Organ Transplantation

Pharmacologic	Biologic
Azathioprine	Polyclonal sera
Cyclosporine	Monoclonal sera (OKT3)
Tacrolimus	Daclizumab
Sirolimus	Basiliximab
Everolimus	Belatacept
Steroids	Alemtuzumab
Mycophenolic acid, mycophenolate mofetil	Rituximab

Immunosuppressive agents are usually used in combination, because no single agent or technique provides adequate therapy. For this reason, agents are often chosen to modulate the immune system at various times after transplantation and to complement each other by suppressing the immune system at different levels or by different mechanisms. Multimodal therapy reduces the toxicity and side effects of individual drugs by enabling lower doses of each while still maintaining an adequate level of immunosuppression (Table 21-6).

TABLE 21-6 Drugs Used for Immunosuppression

Name	Use	Mechanism of Action	Side Effects
Corticosteroids	Maintenance, rejection	Lympholysis, inhibition of IL-1 release	Cushing’s syndrome, dyspepsia, hypertension, osteonecrosis, posttransplant diabetes mellitus
Azathioprine (Imuran)	Maintenance	Inhibition of nucleic acid	Bone marrow depression, veno-

		synthesis	occlusive hepatic disease, arthralgias, pancreatitis, red cell aplasia
Cyclosporine (Sandimmune, Neoral, Gengraf)	Maintenance	Inhibition of secretion and formation of IL-2 (calcineurin inhibitor)	Nephrotoxicity, hypertension, hyperkalemia, hepatotoxicity, hirsutism, gingival hyperplasia, tremors
Tacrolimus (FK-506, Prograf)	Maintenance, treatment of refractory rejection	Inhibition of production of IL-2 (calcineurin inhibitor)	Nephrotoxicity, glucose intolerance, neurotoxicity
Mycophenolic acid (Myfortic), mycophenolate mofetil (CellCept)	Maintenance	Inhibition of inosine monophosphate dehydrogenase	Gastrointestinal intolerance, neutropenia
Sirolimus (Rapamune), everolimus (Zortress)	Maintenance	Inhibition of TOR	Neutropenia, dyslipidemia, impaired wound healing; concern for hepatic artery thrombosis with sirolimus
OKT3 (monoclonal antibody, no longer available in United States)	Treatment of rejection	Depletion of T cells Modulation of CD receptor from surface of T cells	Fever, chills, pulmonary edema, lymphoproliferative disorder
Polyclonal antilymphocyte (ATG, Thymoglobulin)	Induction, treatment of rejection	Depletion of lymphocytes	Anaphylaxis, fever, leukopenia, thrombocytopenia, lymphoproliferative disorders, cytokine-release syndrome
Daclizumab (Zinbryta), basiliximab (Simulect)	Induction	Blockage of IL-2 receptor via CD25	Minimal
Belatacept (Nulojix)	Induction, maintenance	Blockage of T-cell costimulation via CTLA-4	Minimal
Alemtuzumab (Campath)	Induction	Depletion of lymphocytes via CD52	Hypotension, rigors, fever, shortness of breath
Rituximab (Rituxan)	Treatment of rejection	Depletion of B cells via CD20	Cytokine-release syndrome, hypotension, rigors, fevers

TOR, target of rapamycin.

Pharmacologic Agents

Pharmacologic agents can be classified as corticosteroids, calcineurin inhibitors, inhibitors of nucleotide metabolism, inhibitors of the protein TOR (target of rapamycin), or lymphocyte-depleting agents or -receptor blockers. The most commonly used immunosuppressive agents are corticosteroids (prednisone, methylprednisolone). These compounds are used to provide maintenance immunosuppression, and, in higher doses, to treat rejection. Glucocorticoids bind to a cytosolic receptor that translocates to the nucleus, where the complex binds to DNA regulatory sequences. Glucocorticoids decrease the transcription of key cytokines. Steroids are lympholytic—they kill T and B cells and inhibit the release of interleukin-1 from macrophages. Prednisone is the most common steroid preparation used in transplantation. Steroids are initially given at high doses intravenously during the transplant surgery and then tapered after transplantation. The complications of

steroid use are variable and include dyspepsia, cataracts, osteonecrosis, Cushing's syndrome, acne, capillary fragility, and glucose intolerance. Given the significant side effects of steroid therapy, there are many protocols that avoid steroids or withdraw them early in the posttransplant period.

Cyclosporine (CsA, Sandimmune, Neoral, and Gengraf) and tacrolimus (Prograf) are calcineurin inhibitors. They inhibit the expression of multiple genes involved in T-cell activation and proliferation, including IL-2 and other lymphokines. CsA binds to a cytoplasmic immunophilin called cyclophilin, thereby producing a complex that inhibits the calcium-sensitive phosphatase calcineurin. It ultimately prevents the proliferation and maturation of cytotoxic T cells that cause graft rejection. Tacrolimus (FK506, Prograf) is a macrolide antibiotic. Its mechanism of action is similar to that of cyclosporine (inhibiting the production of interleukin-2 and other cytokines) except that it binds to the FK-binding protein. It is more potent than cyclosporine and is now the predominantly used calcineurin inhibitor in the United States. It is used for maintenance immunosuppression in combination with azathioprine or mycophenolate mofetil and sometimes steroids. Both agents cause dose-dependent nephrotoxicity, hypertension, tremors, and hyperkalemia. Cyclosporine may cause hyperlipidemia, hyperuricemia, hepatotoxicity, gingival hyperplasia, and hirsutism. Tacrolimus may cause glucose intolerance and alopecia. Trough levels of cyclosporine and tacrolimus are routinely monitored to ensure maximal therapeutic benefit and to minimize complications.

Since both calcineurin inhibitors are metabolized in the liver by the cytochrome P₄₅₀ system, liver disease and drugs that interact with or are metabolized competitively by that system should be monitored closely for effects on drug levels and toxicity as well as for their own toxicities. Examples of such drugs are barbiturates, phenytoin, imidazole antifungals, macrolide antibiotics, and rifampin.

Azathioprine (Imuran) is an antimetabolite. It is metabolized to its active form, 6-mercaptopurine, by the liver. It acts principally to inhibit the synthesis of nucleic acid. Therefore, it is a relatively nonspecific agent, and it affects all replicating cells of the body. Its major side effect is bone marrow depression manifested by leukopenia and thrombocytopenia. These effects are dose dependent. Other side effects include veno-occlusive hepatic disease, arthralgias, pancreatitis, and red cell aplasia. It is used for baseline immunosuppression but not to treat rejection directly. It is always used with other immunosuppressants. Recently, it has been largely replaced by mycophenolic acid or mycophenolate mofetil (MMF).

MMF (CellCept) and mycophenolic acid are noncompetitive, reversible inhibitors of inosine monophosphate dehydrogenase (the enzyme necessary to convert inosine monophosphate to guanosine monophosphate) and is a specific T- and B-cell antimetabolite. Because only lymphocytes require the *de novo* synthesis of guanosine monophosphate, these agents profoundly inhibit T- and B-cell function. These drugs are used in combination with steroids and cyclosporine or tacrolimus for maintenance therapy. These compounds are particularly effective in transplant populations that are at high risk for rejection (e.g., African Americans, children, previously transplanted patients). Their major side effects are gastrointestinal intolerance and bone marrow suppression.

Sirolimus or rapamycin (Rapamune) and everolimus (Zortress) are macrolide antifungals that interfere with the intracellular signaling pathways of the IL-2-dependent clonal expansion of activated T lymphocytes. Like the calcineurin inhibitors, they bind to a cytoplasm binding protein (FKBP). The ligand engages a protein, mTOR, a key regulatory kinase, which, once inhibited, reduces cytokine-dependent cellular proliferation. Sirolimus is used as an adjunctive agent in combination with prednisone and calcineurin

inhibitors. The major side effects seem to be impaired wound healing, myelosuppression, and hyperlipidemia. There is also evidence of pulmonary toxicity, proteinuria, and painful oral ulcers. Sirolimus has been associated with an increased risk of hepatic artery thrombosis and graft loss following liver transplantation. Everolimus does not have this association and may decrease the risk of hepatocellular carcinoma recurrence following liver transplantation for this indication.

Biologic Agents

Biologic agents are either polyclonal or monoclonal sera that are prepared by immunizing an animal (e.g., horse, rabbit, mouse, and rat) with human lymphocytes or antibodies to specific cellular receptors. The polyclonal sera antithymocyte globulin (thymoglobulin) and antilymphocyte globulin (ATGAM) are beneficial when used as induction therapy during the first 1 or 2 weeks of therapy for solid organ transplant recipients or to treat acute cellular rejection. Induction agents are given in the early peritransplantation period to decrease the risk of acute rejection and possibly of delayed graft function. These agents are generally given to immunologically high-risk patients and those patients receiving early steroid withdrawal. These preparations are usually given intravenously and are never used for maintenance therapy. Monoclonal antibodies have been prepared against various cell surface receptors on the T cell and are directed against specific T-cell subsets, not against the entire T- or B-cell population. One of the earliest antibodies, OKT3, is directed against the CD3 receptor on the T cell and was used for prophylactic induction therapy as well as for treatment of acute cellular rejection. It is no longer available in the United States. The humanized anti-TAC (anti-CD25) monoclonal antibody preparations, daclizumab (Zenapax) and basiliximab (Simulect), block the IL-2 receptor, thus preventing upregulation of T cells. They are used in both induction and maintenance therapies. Alemtuzumab (Campath-1H), a humanized anti-CD52 monoclonal antibody that depletes T and B lymphocytes, natural killer cells, and some monocytes and macrophages, has been used in renal transplantation, with good results. Belatacept (Nulojix) is a fusion protein that blocks CD28-mediated costimulatory signals and is used in maintenance therapy. Rituximab (Rituxan) causes lysis of B lymphocytes that express CD20. It is used to treat acute antibody-mediated rejection in combination with other medications and often with plasmapheresis. The success of a graft depends on the degree of genetic similarity between the donor and the recipient, on the ischemia-reperfusion injury induced by the cold storage, and on the effectiveness of the immunosuppressive means used to alter host response.

END-STAGE RENAL DISEASE AND KIDNEY TRANSPLANTATION

Dialysis

Treatment of end-stage renal failure often involves long-term hemodialysis or peritoneal dialysis to maintain life. Because of the availability of maintenance dialysis, kidney transplantation is usually a nonemergency procedure that allows tissue typing and matching, long-term survival without transplant, and survival after transplant rejection. The principle of dialysis is simple: on one side of the semipermeable membrane is the extracellular fluid of the patient; on the other side of the membrane is the material that is to be discarded. Products of normal metabolism that are not excreted by the failed kidney accumulate in the extracellular fluid, pass through the semipermeable membrane to the dialysate solution, and are discarded. Hemodialysis requires

connection of the patient's vascular space to a dialysis machine. In acute situations, large cannulae are inserted into the venous circulation through the femoral, jugular, or subclavian veins. For long-term hemodialysis, permanent access to the circulation is achieved by the creation of an autologous arteriovenous fistula, connecting an artery to a vein in an easily accessible and reusable area (e.g., brachial artery and cephalic vein just above the anteromedial elbow joint). A conduit of artificial graft may be placed in a subcutaneous tunnel, with one end sewn to an artery and the other to a vein to provide a large caliber shunt for hemodialysis. In peritoneal dialysis, access to the peritoneal membrane requires a transabdominal, indwelling catheter that is used for infusion and drainage of dialysate fluid using the peritoneum as the dialysis membrane.

In patients on dialysis who await a transplant for 2 years, the risk of losing their new kidneys is three times that in the case of those who wait <6 months. Those on dialysis the longest are often sicker at the time of the transplantation and thus will not do as well as those who are on dialysis for a short time. There is 22% mortality in the first year of dialysis and 60% mortality in 5 years. For patients on dialysis, the longer the wait is, the more complications they develop. For most patients, the only mechanism to a preemptive transplant (a transplant prior to starting dialysis) is to identify a living donor who is willing and able to donate a kidney. There are more than 95,000 people waiting for renal transplants. In 2018, there were 14,038 deceased donor renal transplants and 5,812 living donor renal transplants. Most patients who undergo deceased donor kidney transplantation wait 3 to 7 years for transplant, depending on their location.

Renal transplantation is associated with a significantly improved survival compared with hemodialysis in patients with end-stage renal disease. Although a significant selection bias exists, this improved survival is likely a result of a reduced incidence of cardiovascular complications after renal transplantation compared to those remaining on dialysis.

Indications for Transplant

Renal transplantation is regarded by most physicians as the preferred treatment for chronic renal failure. Transplantation is lifesaving and more cost-effective than other modalities of renal-replacement therapy. According to the UNOS, the 1-year graft survival rate for a living donor renal transplant is 97.5% and for a deceased donor transplant is 93.2%. The recipient mortality in the first year is <5%. The donor shortage is the major obstacle to the routine application of renal transplantation. A patient who has end-stage renal failure from any cause may be a candidate for transplant, regardless of the type or duration of dialysis support required. The acceptable age range for kidney recipients is 1 to 70 years, although infants and patients who are older than 70 years of age can be successfully transplanted. The patient should be currently free of infections and free of cancer for at least 5 years. Patients with localized or early stage cancers may undergo transplantation after successful excision of the lesion or after a 2-year wait. Other chronic disease processes should be minor, self-limited, or under control (e.g., a patient with known coronary artery disease should be optimally treated and show cardiovascular stability before undergoing renal transplantation).

Operative Considerations

The renal graft is usually transplanted heterotopically in the extraperitoneal iliac fossa of the pelvis (Figure 21-2). In most cases, the native kidneys are left intact. The right side is generally preferred as the external iliac vessels are more superficial on this side. In theory, the renal graft can be transplanted in any location that has a

suitable recipient artery, vein, and urine conduit or reservoir. The renal artery and renal vein are anastomosed to the common or external iliac artery and vein, respectively. The ureter is attached to the bladder or urinary conduit. Many surgeons use a temporary internal stent across the ureteroneocystostomy to decrease the risk of leak or obstruction of the ureter caused by edema. The bladder is decompressed with a urinary catheter to prevent excess tension on the ureteroneocystostomy and to allow accurate assessment of urine production. When recovering a kidney from a living donor, the left kidney is preferred because of the longer length of the renal vein as compared to the right kidney. In the case of an abnormality of the left kidney (i.e., multiple arteries or veins), the right kidney of a living donor can be used, albeit with slightly more difficulty than a left kidney.

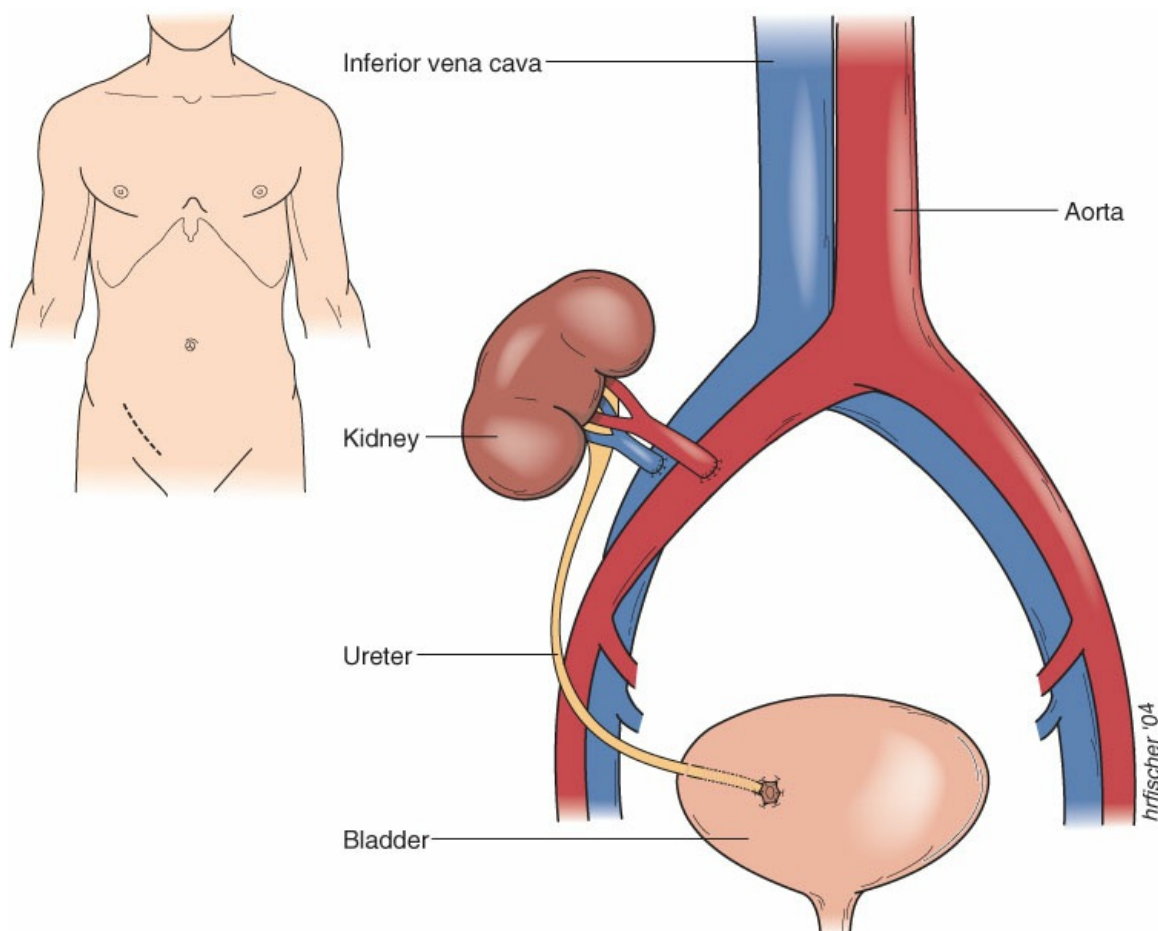

Figure 21-2 A heterotopic human renal allograft in the right extraperitoneal iliac fossa. The renal artery and vein anastomoses are end to side, respectively, to the common iliac artery and vein. A tunneled ureteroneocystostomy allows normal micturition.

Complications

Wound infection is the most common complication after renal transplantation (Table 21-7). Contributory factors include obesity, diabetes, uremia with protein malnutrition, and immunosuppression. Typically, the characteristic findings of fever, local erythema, swelling, and drainage present 4 to 7 days after surgery. The prevalence of thrombosis of the transplant artery or vein is 1%. Clinically, acute anuria raises the concern for

the presence of graft thrombosis. Doppler ultrasonography or radionuclide scanning show greatly decreased or no flow to the graft. If the index of suspicion for thrombosis is high—for example, an uneventful live donor graft that does not diurese postoperatively—the patient should be taken back to the operating room for immediate exploration. Characteristically, significant bleeding requiring a return to the operating room presents in the early postoperative period with tachycardia, hypotension, and a falling hematocrit after volume resuscitation. Bleeding is more likely in renal transplant recipients than in normal patients because of decreased platelet adhesiveness secondary to uremia. The prevalence of urine leak is approximately 2%. A large urine leak at the ureter-to-bladder anastomosis caused by a technical flaw results in a rapid fall-off in urine output in the early postoperative period. Ureteral necrosis and leak may be due to procurement errors (e.g., degloving) or ischemia from rejection-induced vasculitis and thrombosis of periureteral blood supply. Obstruction occurs in about 2% of renal transplants. Decompression can be accomplished by percutaneous, endourologic, open operative approaches, or a combination of modalities. Delayed graft function, commonly defined as the need for dialysis in the first week following transplant, occurs in up to 30% of deceased donor renal transplants. Risk factors for delayed graft function include advanced donor age, donor acute kidney injury, prolonged cold storage time, and previous transplant in the recipient.

TABLE 21-7 Complications of Renal Transplantation

Type	Early	Late
Renal	Massive diuresis Delayed graft function Ureter anastomotic leak Hemorrhage Lymphocele Rupture Thrombosis	Ureteric stenosis Vascular anastomotic stenosis Recurrent primary renal disease Rejection Neoplasia
Nonrenal	Infection Cardiovascular event (MI, CVA) Diabetes mellitus Steroid-induced acne Peptic ulcer disease	Infection Progressive atherosclerotic vascular disorders, hypertension Posttransplant lymphoproliferative disorder

CVA, cerebrovascular accident; MI, myocardial infarction.

Nonrenal early complications include infections and cardiovascular events (e.g., postoperative myocardial infarction, cerebrovascular accident, deep vein thrombosis). Kidney transplant recipients are usually treated prophylactically for ulcer disease with an H₂-receptor blocker. Infections are the most common complications (see Figure 21-3 for timing of infections in relation to transplantation). They may be common (e.g., pneumococcal pneumonia) or unusual (e.g., necrotizing fasciitis from a rare fungus). Organisms that cause clinical infection in the immunosuppressed host include cytomegalovirus (CMV), common bacteria, fungi, and protozoa such as *Pneumocystis (carinii) jiroveci*. For this reason, all patients receive antifungals and prophylaxis for *Pneumocystis*, commonly with trimethoprim sulfamethoxazole. CMV infection is one of the most common infections post transplant. It is manifested by fever, malaise, weakness, gastrointestinal

bleeding, and esophagitis. The disease results from the infection of a seronegative recipient by a positive donor or from reactivation of the recipient endogenous viral load by excessive immunosuppression, especially in the context of biologic agents. Prophylactic therapy with valganciclovir is commonly used.

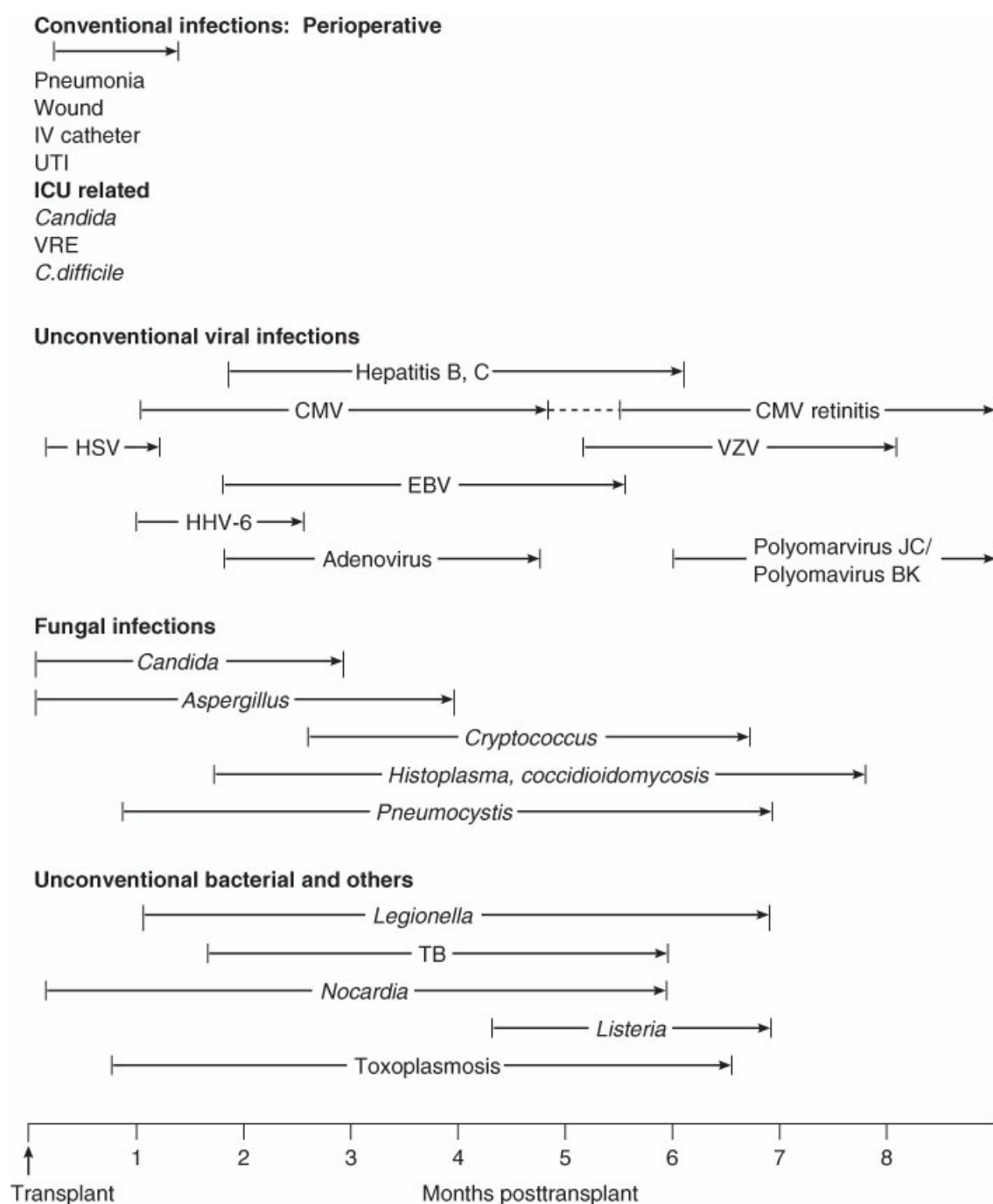

Figure 21-3 Timing of infections in relation to transplantation. CMV, cytomegalovirus; EBV, Epstein-Barr virus; HHV, human herpesvirus; HSV, herpes simplex viruses; ICU, intensive care unit; IV, intravenous; TB, tuberculosis; UTI, urinary tract infection; VRE, vancomycin resistant enterococci; VZV, varicella zoster virus.

Prognosis

The results of kidney transplantation have improved since 1975. Functional graft survival rates of 80% to 88%

for deceased kidneys and 95% for living related donor organs at 1 year are now common (Table 21-8). In addition, patient survival now exceeds 95% at 1 year. Rates of infection-related deaths have fallen drastically. These improvements are the result of better selection of patients with end-stage renal failure and recognition of the limits of antirejection therapy. Overuse of immunosuppressive therapy does not result in better graft survival and is detrimental to patient survival. The loss of a renal allograft requires a return to dialysis, but second and subsequent renal allografts are often performed successfully.

TABLE 21-8 1-Year Adjusted Graft and Patient Survival by Organ

	Graft (%)	Patient (%)
Kidney: deceased donor	93.2	96.2
Kidney: living donor	97.5	98.8
Pancreas: transplant alone	— ^a	99.2
Pancreas after kidney	— ^a	96
Kidney-pancreas: kidney	96.9	98
Kidney-pancreas: pancreas	— ^a	98
Liver: deceased donor	89.1	91.2
Liver: living donor	88.0	92.3
Intestine	78	82.3 (pediatric)
Heart	— ^a	90.1
Lung	86.7	87.4

^aDefinition of pancreas graft failure is variable.

From Hart A, Smith JM, Skeans MA. OPTN/SRTR 2016 annual report. *Am J Transplant*. 2018;18(S1):1–503; Figure PA63.

Although complications occur, kidney transplantation is the model of solid organ replacement therapy. In the United States, nearly 20,000 patients undergo this procedure annually.

PANCREAS AND ISLET CELL TRANSPLANTATION

Indications

Pancreatic transplantation is the only form of treatment of type I diabetes mellitus that establishes a long-term, insulin-independent, normoglycemic state. To achieve this end, whole-organ, segmental, or islet-cell transplantation is offered to patients who have this disease. Increasingly, simultaneous kidney-pancreas transplantation is being offered to selected patients with type II diabetes already requiring kidney transplantation. In 2017, there were 213 pancreas-alone transplants and 789 simultaneous kidney-pancreas transplants. Although successful whole-organ or islet-cell-only transplantation affords the patient normoglycemia, the effect of pancreatic transplantation on the chronic complications of diabetes mellitus is less clear. However, peripheral neuropathy may improve, and diabetic retinopathy may stabilize. In patients who undergo simultaneous kidney-pancreas transplants, the kidney may be protected because glomerular and

mesangial changes (signs of early diabetic damage) are absent from the kidney after simultaneous kidney–pancreas transplantation. Unfortunately, the effects of pancreatic transplantation on the main causes of morbidity and mortality in diabetic patients (e.g., vascular disease, infection) are missing. The last two decades of work in this field have shown that patients who have diabetes and functioning pancreatic grafts could enjoy perfect metabolic control and freedom from dietary restrictions.

Operative Considerations: Whole-Organ Pancreas Transplantation

Procedure

The donor pancreas and duodenal C-loop are transplanted together into the recipient (Figure 21-4). The operation is performed in an intraperitoneal location. The arterial supply of the pancreas, including the splenic and superior mesenteric arteries, is reconstructed using a donor iliac artery Y-graft, which is anastomosed to the recipient iliac artery. The pancreatic venous drainage (donor portal vein) may be attached to the recipient iliac vein (systemic drainage) or the recipient superior mesenteric vein (portal drainage). The donor duodenal C-loop is used to drain the donor pancreatic exocrine secretions. The donor duodenum may be drained to the recipient's jejunum (enteric drainage) or the recipient's bladder (bladder drainage). Enteric drainage is the more common practice despite the increased morbidity of a leak at this anastomosis. Although controversy exists regarding the optimal surgical technique, excellent survival rates and similar rates of complications are achieved with all techniques. There may be a physiologic advantage to portal drainage of the pancreas allograft, which replicates normal physiology and allows first-pass metabolism of insulin via the liver. Pancreas graft function and readmissions are similar, regardless of surgical technique.

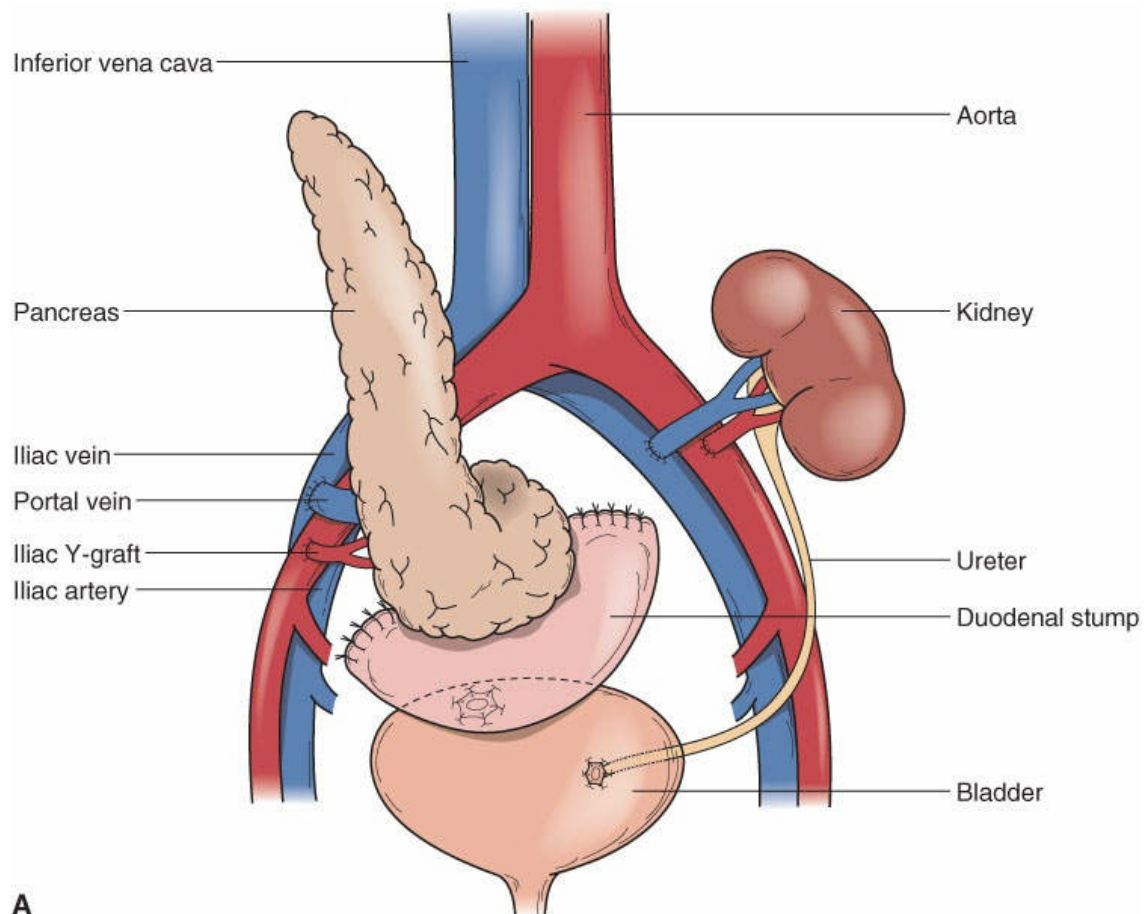

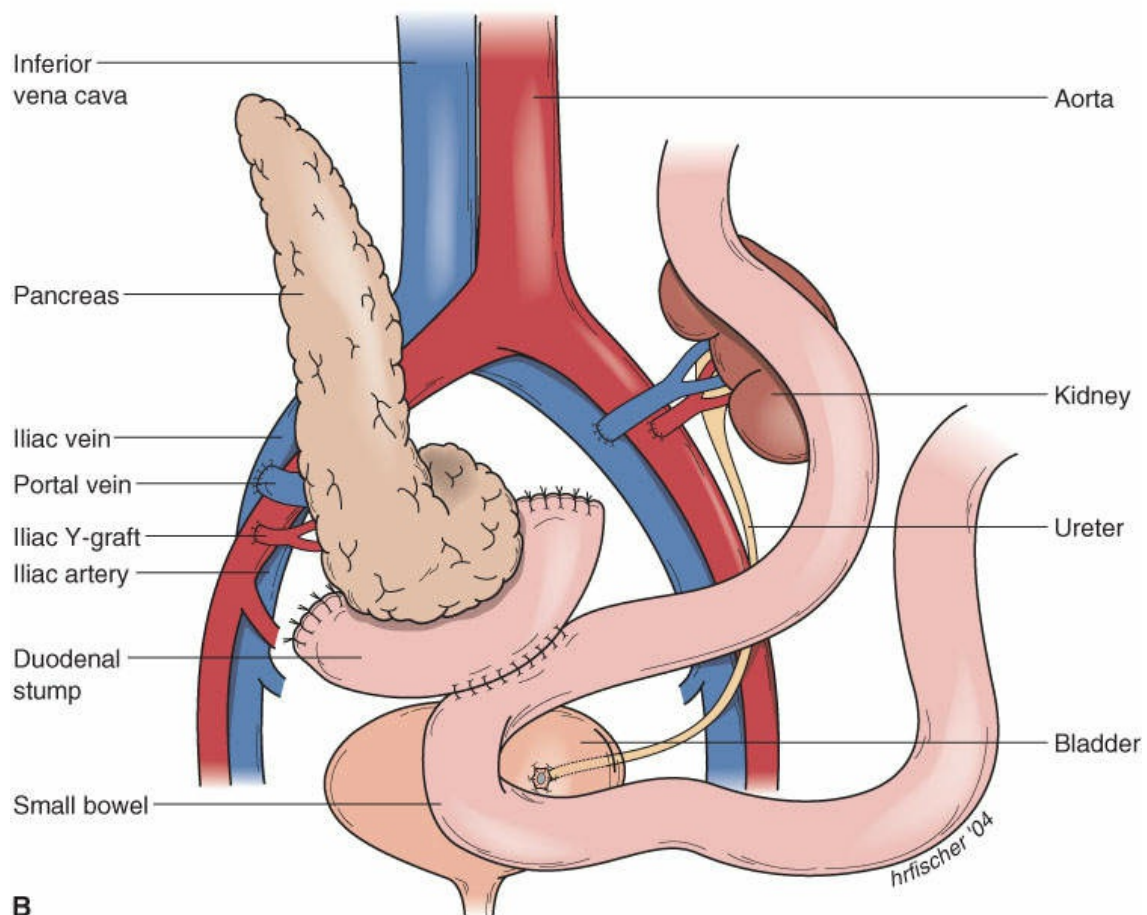

Figure 21-4 Pancreatic transplants using bladder (A) or enteric (B) drainage.

Complications

The postoperative course of combined whole-organ pancreas or pancreas–kidney transplantation is more complicated than that of kidney transplantation alone. More episodes of rejection occur, and they require more immunosuppression. Subsequently, the patients have more infectious complications and longer hospital stays. The frequency of graft loss caused by thrombosis is roughly 10%. Urinary complications (e.g., infection, leakage, minor bleeding) are greater in pancreas transplant patients if the anastomosis is performed to the bladder. In the long term, patients with bladder-drained pancreas grafts may suffer local complications from irritation of the bladder and perineum by pancreatic enzymes as well as large bicarbonate losses. Pancreas-alone transplants have similar complications, including anastomotic leak, vascular thrombosis, and urinary complications, but rejection episodes are more difficult to monitor. Elevation of serum amylase or lipase should prompt investigation for local complications, pancreatitis, or rejection; hyperglycemia occurs only after a large proportion of islet cell mass has been lost and is a very late sign of rejection. When transplanted with a kidney, pancreas rejection may be suspected on the basis of concurrent kidney rejection and elevated serum creatinine. Discordant rejection (rejection of one organ but not the other) is possible but uncommon.

Prognosis

The success rates for whole-organ pancreas transplantation approach those for other solid organ transplantations. National data demonstrate patient survival rates of over 95%. Graft loss is variably defined by transplant centers, and national data are not currently available. These rates are comparable to those for renal transplantation. Patients who undergo successful pancreatic transplants report an increased sense of well-being and better overall rehabilitation.

Islet Cell Transplantation

Islet cell transplantation offers the potential for long-lasting strict glucose control. Recent strides have been made by increasing the number of viable islets from a donor pancreas with the use of new, gentler digesting agents. Techniques to culture or freeze the islets may eventually provide an islet banking and distribution system for elective transplantation. The proper delivery system for islets is still debatable. Current options include injection into the portal vein, placement under the renal capsule, and encapsulation into immunoisolated chambers. The increased rejection rate, the need for large numbers of islets, and the small number of donors relative to the large potential recipient pool have held back the widespread implementation of islet cell transplantation. Initial trials have not resulted in complete or uniform insulin independence in recipients but work to optimize the processes continues.

LIVER TRANSPLANTATION

Indications

Liver transplantation is indicated in patients with decompensated liver disease who have failed medical therapy. Clinical signs of decompensated liver failure include ascites or spontaneous bacterial peritonitis,

hepatic encephalopathy, jaundice, esophageal or gastric varices or bleeding, and peripheral edema. To be considered a candidate for liver transplantation, a patient should have no evidence of malignancy other than small incidental hepatocellular (HCC) tumors and should be free of infection and active substance abuse at the time of transplantation. Current recommendations for transplantation in the presence of incidental hepatocellular tumors are that liver transplantation is indicated in patients with limited HCC (stage I to II, i.e., T1 or T2, NO, MO disease or down-staged to this level) and no evidence of invasion of large vascular structures or extrahepatic disease. The prognostic value of high α -fetoprotein (AFP) levels is controversial, although recurrence is more frequent with higher AFP values over 500, probably because of either more extensive disease in the liver than noted on preoperative imaging or occult extrahepatic disease. The best results are obtained if transplantation is carried out before the onset of terminal events associated with end-stage liver failure. Acute liver failure may also be treated with urgent liver transplantation in selected cases. Acute liver failure is defined with the onset of encephalopathy within 8 weeks of the liver injury. Patients with acute liver failure are at risk for cerebral edema and may require invasive intracranial pressure monitoring for treatment while awaiting urgent transplantation. Table 21-9 lists diseases that are treated by liver transplantation.

TABLE 21-9 Diseases Treated with Liver Transplantation

Chronic Liver Disease	Acute Liver Failure
Hepatitis C, hepatitis B	Toxic ingestion (acetaminophen, many others)
Alcoholic liver disease	Mushroom ingestion (<i>Amanita</i> , others)
Nonalcoholic steatohepatitis	Acute Wilson's disease
Cholestatic liver disease (primary biliary cirrhosis, primary sclerosing cholangitis)	Acute hepatitis B infection, other viral infections
Metabolic liver disease (Wilson's disease, α -1-antitrypsin disease, hemochromatosis)	
Vascular disease (Budd-Chiari syndrome)	
Hepatocellular carcinoma	
Autoimmune hepatitis	

Cirrhosis secondary to infection with hepatitis C is now the most common indication for liver transplantation in the United States. Given the success of treating hepatitis C infection with direct-acting antiviral agents and the increasing obesity epidemic, nonalcoholic steatohepatitis will be the most common indication for liver transplantation in the near future. Waiting times before transplantation may be 1 year or longer, depending on the availability of organs and the condition of the recipient. Patients with cirrhosis are prioritized on the waiting list according to their MELD-Na score. The MELD-Na score is a numerical scale ranging from 6 to 40 (the higher the value, the more severely ill the patient) calculated using the patient's serum bilirubin, international normalized ratio (INR), creatinine, and sodium (see Chapter 20).

Patients with acute liver failure receive priority on the liver waiting list. Liver donor/recipients are matched

by blood group only, and a crossmatch is not required. The only priority exception to MELD-Na is a category known as status 1. Status 1 patients have acute (sudden and severe onset) liver failure and a life expectancy of hours to a few days without a transplant. Less than 1% of liver transplant candidates fall into this category. All other liver transplant candidates aged 14 and older are prioritized by the MELD-Na system. Extra MELD-Na points are given to patients with conditions that increase their mortality but are not reflected in the laboratory-based MELD-Na score. Examples of MELD-exception categories include patients with small hepatocellular carcinomas, hepatopulmonary syndrome, primary oxaluria, and portopulmonary hypertension. A patient's score may go up or down over time depending on the status of his or her liver disease. Most candidates will have their MELD-Na score assessed a number of times while they are on the waiting list. This will help ensure that donated livers go to the patients in greatest need at that moment.

Operative Considerations

The liver may be placed in an orthotopic location (after removal of the recipient's entire liver and vena cava) or in a heterotopic location (in which the vena cava is left in place). In the orthotopic position, the vena cava is connected above and below the liver (Figure 21-5). In the heterotopic location, the donor vena cava is attached to the recipient vena cava or hepatic vein stumps, a technique called "the piggyback." The donor hepatic artery is sewn to the recipient artery, and the donor portal vein is sewn to the recipient portal vein. Biliary drainage is commonly achieved either by duct-to-duct anastomosis or by Roux-en-Y choledochojejunostomy.

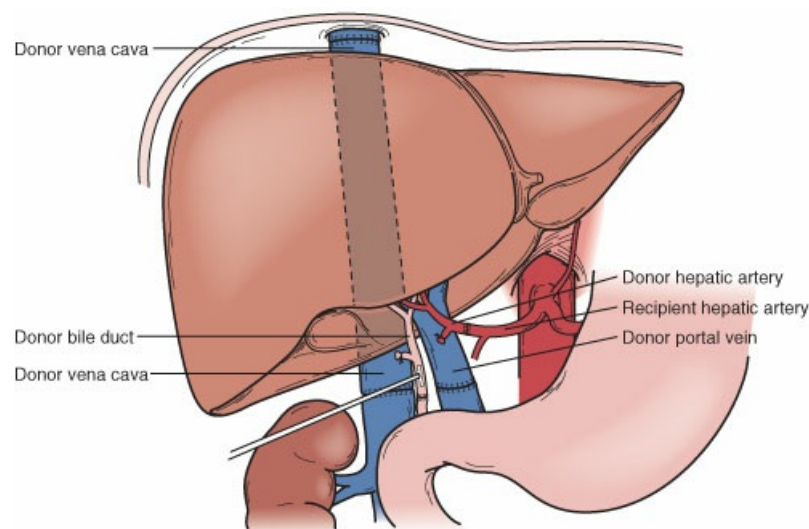

Figure 21-5 An orthotopic human hepatic allograft. End-to-end vascular anastomoses connect the donor and recipient hepatic artery, portal vein, and vena cava both suprahepatically and infrahepatically. The most commonly used common bile duct-to-duct anastomosis is shown.

One requirement for hepatic transplantation is size match between the donor and recipient livers. This match is particularly difficult to obtain in a timely manner in small children. This problem led to the introduction of reduced size livers, usually the left lobe or lateral segment. The resulting segment of liver, its blood supply, and the bile duct are implanted into the recipient. The success rate with this procedure is

equivalent to that of whole liver grafts, and it is even used for adult recipients. In fact, split livers are used to provide transplants to two recipients from a single deceased donor. In recent years, the demand for liver transplantation has exceeded the supply of cadaveric organs, leading to the introduction of living donor liver transplantation in adults as well as children. In adults, the right or left lobe of the liver is removed from a living donor and transplanted into the recipient (Figure 21-6). In children, the smaller left lobe is usually removed from the donor. The greatest percent increase in organs for transplantation in the past 20 years has been seen in liver grafts from living donors (see Table 21-1).

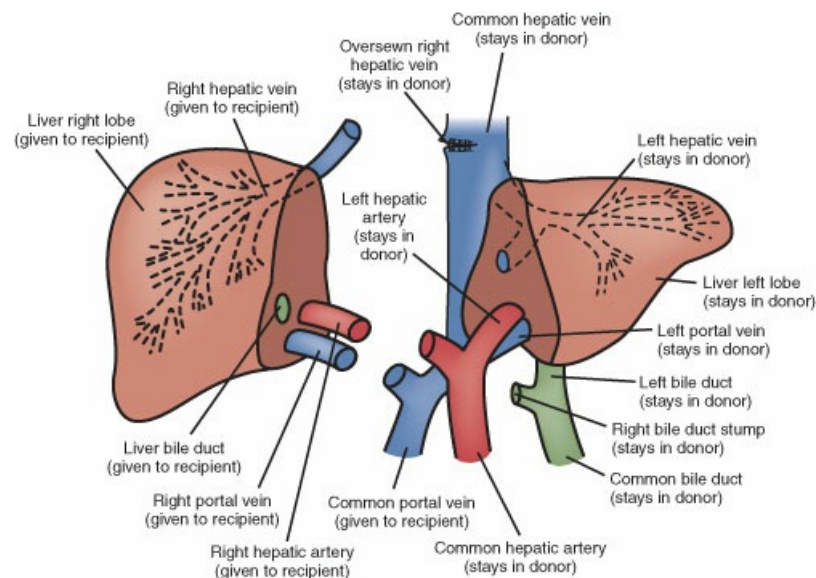

Figure 21-6 Living donor right hepatectomy. The right hepatic duct, hepatic artery, and right portal vein are divided after division of the liver.

Complications

Complications of liver transplantation may be categorized as immunologic, technical, infectious, drug-related, systemic, or related to poor graft function (Table 21-10). Acute rejection may occur, but it is usually less common and milder than that seen in kidney transplantation. Chronic rejection may be an indication for retransplantation. Primary nonfunction is a condition in which the transplanted liver fails to function and is an indication for emergency retransplantation. Various degrees of graft dysfunction may occur and may usually be managed supportively. Untreated hepatic artery thrombosis occurring in the first week of transplantation is a devastating complication and is also an indication for urgent retransplantation. Unlike the native liver, the transplanted liver is almost totally dependent on blood supply from the hepatic artery in order to maintain the integrity of the biliary tree. Hepatic artery ischemia may therefore lead to biliary strictures. Cardiac, respiratory, and renal complications may occur after any major surgery, and liver transplantation is no exception. Late complications of liver transplantation include recurrent disease, chronic rejection, and toxicity from immunosuppressive drug therapy.

TABLE 21-10 Postoperative Complications of Liver Transplantation

Complications

Immunologic	Acute rejection Chronic rejection
Technical	Bleeding Hepatic artery stenosis or thrombosis Portal vein stenosis or thrombosis Biliary leak or stricture
Graft function	Primary nonfunction Slow graft function or graft dysfunction
Infection	Bacterial Fungal Viral
Systemic	Cardiac event (ischemia, congestive heart failure) Respiratory failure Renal failure
Drug-related	Nephrotoxicity Hypertension
Recurrent disease	HBV, HCV, autoimmune, PSC, PBC, alcohol

HBV, hepatitis B virus; HCV, hepatitis C virus; PBC, primary biliary cholangitis; PSC, primary sclerosing cholangitis.

Prognosis

Patient and graft survival rates in liver transplantation approach 90% at 1 year for patients who are operated on before the terminal phase of their disease. In patients who are hospitalized in the ICU at the time of transplantation, survival statistics for both the operation and the postoperative period are lower.

HEART AND HEART-LUNG TRANSPLANTATION

Heart Transplantation

Indications

The indication for heart transplantation is end-stage cardiac disease not amenable to other medical or surgical therapy (Table 21-11).

TABLE 21-11 Indications for Cardiac Transplantation

Adult
Cardiac ischemia/cardiac fatigue
Nonischemic cardiomyopathy
Valvular heart disease
Congenital heart disease (adult)
Pediatric
Cardiomyopathy
Congenital heart disease

Age is not an absolute contraindication, although many centers are increasingly selective with candidates over 70 years of age. Oxygen consumption at maximal exercise, a peak VO_2 of <12 to 14 mL/kg/minute, has been used as an objective criterion for candidacy for transplantation. The patient must be free of infection and neoplasm and have full potential for rehabilitation. Specific indications for heart transplantation include idiopathic cardiomyopathy, viral cardiomyopathy, ischemic cardiac disease, postpartum cardiomyopathy, terminal cardiac valvular disease, and hypertensive cardiomyopathy. Many patients are maintained on ventricular assist devices as a bridge to transplantation. Severe pulmonary hypertension with a fixed pulmonary vascular resistance of greater than 3 Wood's units at rest with optimal medical management is a contraindication to heart transplantation alone, and heart-lung transplantation should be considered. Cardiac transplantation is most often performed in adults because many congenital cardiac defects can be corrected surgically. However, neonatal and pediatric cardiac transplantation is also performed successfully.

Operative Considerations

The ideal cardiac preservation time is under 6 hours. Thus, donor and recipient surgeries are scheduled to coincide. Since the number of donors is far exceeded by the number of potential recipients, and cold time is an important consideration, hearts are distributed through the UNOS computer system to the sickest patients. These patients, who usually require mechanical or medical support in the ICU, are in a hospital that is close enough to the donor hospital to enable implantation within the prescribed cold ischemia limits.

The usual cardiac transplant is a size-matched ABO-matched orthotopic allograft. Tissue typing is usually not done preoperatively. The recipient heart is removed, and the donor heart is sewn into place by attaching the left and right atria of the donor heart to the left and right atria of the recipient. The pulmonary artery and aortic anastomoses are completed (Figure 21-7). The heart is resuscitated and allowed to take over support of the recipient. Heterotopic grafts (transplanted heart placed alongside the native heart) are rarely used.

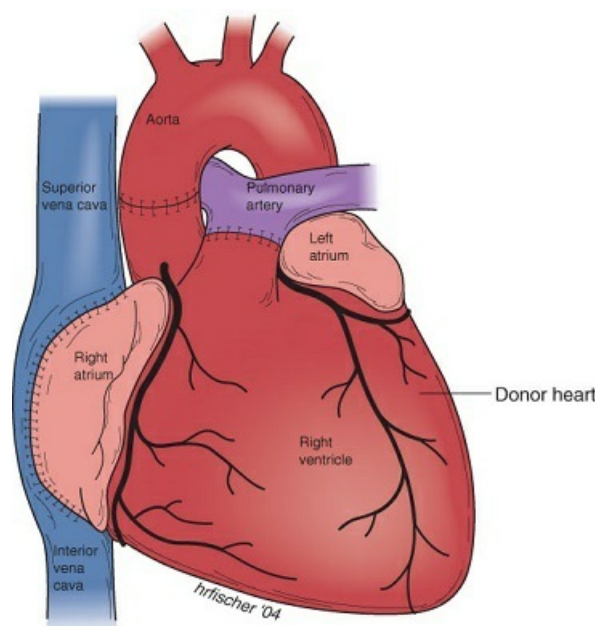

Figure 21-7 An orthotopic human cardiac allograft. The left and right atria of the graft are sutured to the most

posterior atrial walls, which remain intact in the recipient. End-to-end anastomoses of the pulmonary artery and aorta are completed before the transplanted heart is resuscitated and cardiopulmonary bypass support is terminated.

Complications

The complications of cardiac transplantation are largely infection and rejection, with ensuing progressive cardiac failure. Early postoperative problems, in addition to infection, include respiratory, renal, and cerebrovascular complications. Late problems are limited to chronic allograft rejection and the long-term effects of immunosuppressive therapy, including calcineurin-inhibitor-induced nephropathy. Accelerated coronary artery disease occurs in some patients and may be related to chronic rejection. Retransplantation and percutaneous transluminal angioplasty are performed for this problem. The most common cancers associated with cardiac transplants are skin cancers, posttransplant lymphoproliferative disorder, and lung cancer.

Prognosis

Newer immunosuppressive agents and the serial use of endomyocardial biopsy to diagnose rejection have improved the outcome of cardiac transplantation. The current 1-year graft and patient survival rate is 90% or higher, the 3-year rate is 75% to 85%, and the 5-year rate is 70% to 80%. In the first year, mortality associated with cardiac transplants is often caused by graft failure, non-CMV infection, and multiorgan failure. Beyond 5 years, cardiac allograft vasculopathy, cancer, and non-CMV infection account for the majority of deaths.

Heart–Lung Transplantation

Heart–lung transplantation is performed when severe pulmonary hypertension accompanies cardiac disease. It is also performed for congenital heart disease such as Eisenmenger’s syndrome. It may sometimes be used in a “domino procedure,” where heart and lung are given to one recipient with cystic fibrosis and his normal heart is given to someone else who requires a heart transplant. In addition to the complications of cardiac transplantation, complications of heart–lung transplantation include restrictive fibrosis of the lung. Acute and chronic rejection of the lung may be manifested by bronchiolitis. The 1-year survival rate for heart–lung transplant recipients is 80%.

LUNG TRANSPLANTATION

Indications

Single-lung and sequential double-lung transplantations are performed for patients with α_1 -antitrypsin deficiency, interstitial pulmonary fibrosis, primary pulmonary hypertension, and cystic fibrosis and chronic obstructive pulmonary disease (Table 21-12). Single- or double-lung transplantation can provide total pulmonary function to patients with end-stage pulmonary disease without suppuration and concomitant cardiac failure.

TABLE 21-12 Indications for Lung Transplantation
Chronic obstructive pulmonary disease

Pulmonary fibrosis
Cystic fibrosis
α_1-antitrypsin deficiency
Pulmonary artery hypertension

A forced expiratory volume (FEV_1) of <25%, partial pressure of carbon dioxide ($PaCO_2$) of >55 torr or an elevated pulmonary artery pressure in the presence of deteriorating clinical function are good indicators of the need for pulmonary transplantation. Severe coronary artery disease and lung cancer are contraindications to lung transplantation. Recipients must be free of infection and are usually younger than 65 years of age. The donor and the recipient must be of equivalent height and weight. Living donor lobar donation is possible, especially if the recipient is a child. Since the number of recipients is greater than the number of lungs available, a reasonably equitable system called the Lung Allocation Score (LAS) has been developed for potential recipients over 12 years. It takes into account patient disease, extent of diseased lung, functional status, and comorbidities to try to find a balance between urgency of need and likelihood of a favorable outcome.

Complications

Rejection is the most common complication. It is diagnosed by the appearance of infiltrates on chest x-ray and is confirmed with transbronchial or transthoracic needle biopsy and bronchioalveolar lavage, showing infiltrating, mononuclear cells, endotheliitis, or alveolar necrosis. Breakdown of the bronchial anastomosis is a dreaded complication that occurs in 5% of transplants. For this reason, to enhance healing, the dose of steroids is kept as low as possible. The use of calcineurin inhibitors has enabled lower steroid use. In lung transplantation, acute and chronic rejection of the lung may be manifested by bronchiolitis. Obliterative bronchiolitis is the primary manifestation of chronic rejection and is the greatest cause of long-term mortality. It is diagnosed by biopsy. Early mortality is associated with unsuspected donor lung injury and reperfusion injury. Pulmonary infection with bacteria, fungi, or CMV is common in the postoperative period. Bronchioalveolar lavage is useful to direct antibiotic therapy.

Operative Considerations

The surgery is performed through a posterolateral thoracotomy for single-lung transplants and through a transverse thoracotomy for double-lung transplants. The donor pulmonary veins are sewn to a left atrial recipient cuff after the sleeve bronchial anastomosis is performed. Finally, the pulmonary arteries are anastomosed. Care must be taken to avoid fluid overload to minimize lung edema in the postoperative period.

Prognosis

Patient survival rates for lung transplantation are 88% at 1 year, 70% at 3 years, and 56% at 5 years. Bilateral lung transplant patients have better survival than single-lung recipients. Double-lung transplantation is preferred in situations where there has been chronic lung infection in cystic fibrosis or bronchiectasis. In single-lung transplantation, residual infection may be transferred from the native to the transplant lung. Also,

in extensive emphysema where there is the possibility of air trapping in the native lung and mediastinal shift compressing the transplanted lung, double-lung transplant is recommended.

INTESTINAL TRANSPLANTATION

Bowel transplantation was first attempted in humans during the 1960s. At that time, patients were dying of starvation after having a large portion of their bowel removed because of disease or trauma. Parenteral (intravenous) feeding was not yet available, and surgeons hoped that the transplanted bowel would function normally. These first intestinal transplant patients died, however, from technical complications, rejection, or infection. Successful intestinal transplants were not performed until the mid-1980s. Intestinal transplantation is often performed in centers with extensive experience managing intestinal failure and short-gut syndrome. Intestinal rehabilitation may include strategies to optimize nutritional support and offer other surgical interventions, including bowel lengthening and tapering procedures such as the serial transverse enteroplasty procedure (STEP). For patients who require transplantation, many patients have been able to stop total parenteral nutrition (TPN), resume a normal diet, and enjoy a healthy lifestyle after intestinal transplantation.

Indications

Short-gut syndrome, the prime indication for small intestinal transplantation, has an incidence of two to three per 1 million population. The syndrome is the result of many intestinal disorders, including intestinal strangulation or infarction from midgut volvulus, obstruction, or internal hernias; trauma; and vascular accidents of the mesenteric vessels. Other associated diseases include Crohn's disease, low-grade tumors, and necrotizing enterocolitis. Candidates for transplantation must depend on parenteral nutrition. Some transplant centers perform cluster-graft transplantation, including liver, pancreas, and small bowel, after upper abdominal exenteration.

The contraindications of intestinal transplantation are essentially the same as those in other types of transplants and include significant coexistent medical conditions that have no potential for improvement following transplantation, and active uncontrolled infection or malignancy that is not eliminated by the transplant process.

The number of intestinal transplants performed peaked in the early 2000s at nearly 200 per year. Still, major issues remain, such as the extremely high mortality in patients on the waiting list and the organ shortage. Another issue is the difficult balance between appropriate immunosuppression in order to avoid rejection and overimmunosuppression with its devastating complications. This issue makes the development of markers to detect early rejection imperative.

Operative Considerations

The donor bowel most often comes from a deceased donor, although segmental living donor intestinal transplants are performed very rarely. A segment of small bowel at least 100 to 150 cm long is necessary to provide an adequate absorptive surface. The allograft may be heterotopic or orthotopic. The proximal end of the bowel is anastomosed to the recipient's proximal GI tract, whereas the distal end is usually brought up to the abdominal wall as an ileostomy. The approach allows easy observation and biopsy to monitor rejection or

ischemia. The venous anastomosis to the graft is usually performed to the recipient vena cava but may be to the portal vein. The arterial anastomosis is performed to the abdominal aorta.

Complications

Complications include rejection, graft-versus-host disease, and sepsis from the translocation of bacteria through the bowel mucosal barriers.

Prognosis

The 1-year adjusted patient and graft survival are both 77%, 3-year survival is 61%, and 5-year survival is 51%.

VASCULARIZED COMPOSITE ALLOGRAFT TRANSPLANTATION

Recognizing the success of solid organ transplantation and responding to unique needs of patients who have suffered the loss of external body components, transplantation of vascularized composite allografts (VCAs) has become more common in the past 5 years. VCAs include multiple types of tissue such as skin, bone, muscle, blood vessels, and nerves transplanted as a functional unit. Examples of transplanted VCAs include arm/hand, face, penis, and uterus allografts. These transplants often involve physicians with expertise in diverse fields, including plastic surgery, vascular surgery, solid organ transplantation, psychology/psychiatry, obstetrics and gynecology, and physical and occupational therapies. Given the small number of VCA transplants performed to date, meaningful statistical analysis of graft survival and functional status is not yet available.

SUGGESTED READINGS

- Chapman JR, Webster AC, Wong G. Cancer in the transplant recipient. *Cold Spring Harb Perspect Med*. 2013;3:a015677.
- Fishman JA. Infection in organ transplantation. *Am J Transplant*. 2017;17:856–879.
- Hart A, Smith JM, Skeans MA, et al. OPTN/SRTR 2014 annual data report: kidney. *Am J Transplant*. 2016;16(S2):11–46.
- Kim WR, Lake JR, Smith JM, et al. OPTN/SRTR 2014 annual data report: liver. *Am J Transplant*. 2016;16(S2):69–98.
- Lim MA, Kohli JK, Blood RD. Immunosuppression for kidney transplantation: where are we now and where are we going? *Transplant Rev*. 2017;31:10–17.

Sample Questions

Questions

Choose the best answer for each question.

1. Which of the following is a true statement about organ donation in the United States?
A. Over the past 20 years, the number of transplanted organs has increased largely because of an

- increase in the number of living donors (both related and unrelated).
- B. Grafts from living donors and deceased donors have equivalent graft survival and immediate graft function.
 - C. In the deceased donor pool, the most rapid increase in the rate of organ recovery has occurred in the category of donation after cardiac death.
 - D. Because of the time-sensitive nature of organ recovery after cardiac death, the procurement team is intimately involved in the declaration of death.
 - E. Pronouncement of brain death requires both clinical criteria and a confirmatory study to support the diagnosis of brain death.
2. A 37-year-old man is brought to the emergency department after he attempted suicide by hanging. Cardiopulmonary resuscitation was performed at the scene with return of spontaneous circulation, and he was intubated at the scene. He lacks pupillary light reflex and corneal reflex on exam, and computed tomography of the head is significant for findings of anoxic brain injury. What is the next best step to determine brain death?
- A. Check for sustained apnea when disconnecting respirator
 - B. Perform transcranial Doppler ultrasonography
 - C. Perform electroencephalography
 - D. Check urine or serum drug screen for intoxication or sedative medication
 - E. Obtain a neurology consultation
3. Which of the following statements is true concerning immunity for clinical transplantation?
- A. A patient with a history of prior transplant will have a low panel-reactive antibody.
 - B. Donor-specific anti-HLA antibodies are formed within the first few hours after transplantation.
 - C. HLA matching is important for heart, pancreas, and liver transplantation.
 - D. A crossmatch assay determines if there are preformed antibodies in the recipient's serum, which will react with antigens on the cell surface of the potential donor's lymphocytes.
 - E. Bone, skin, dura, and other cryopreserved or lyophilized tissues require ABO typing and crossmatching because their immunogenic activity is increased as a result of the preservation.
4. A 65-year-old man with end-stage renal disease underwent a deceased donor kidney transplantation. On postoperative day two, he experiences tremors and has hyperkalemia despite good allograft function. His current immunosuppression regimen includes antithymocyte globulin, tacrolimus, mycophenolate mofetil, and prednisone. Which one of his drugs is the potential offending agent?
- A. Antithymocyte globulin
 - B. Tacrolimus
 - C. Mycophenolate mofetil
 - D. Prednisone
 - E. None of the above

5. A 45-year-old woman presents with end-stage liver disease due to chronic hepatitis C infection. You are trying to calculate her MELD-Na score. Which of the following is NOT a component of the MELD-Na calculation?
- A. Serum sodium
 - B. Serum albumin
 - C. Serum bilirubin
 - D. Serum creatinine
 - E. International normalized ratio (INR)

Answers and Explanations

1. Answer: C

The number of transplanted organs has increased by 61% over the past 20 years with the most rapid increase in the rate of organ recovery from deceased persons after cardiac death. To avoid obvious conflicts of interest, neither the surgeon who recovers the organs nor any personnel involved in transplantation can participate in end-of-life care or the declaration of death. Grafts from living donors have increased graft survival and immediate graft function compared to grafts from deceased donors. For more information on this topic, please see the section on Organ and Tissue Donation.

2. Answer: D

Clinical criteria for determining cessation of brain function include absence of spontaneous respirations or sustained apnea when disconnecting respirator, absence of pupillary light reflex, and absence of corneal reflex. However, clinical situations that mimic complete unresponsiveness such as barbiturate or opiate overdose, profound hypothermia, or severe metabolic derangements must be excluded or corrected prior to the clinical exam. For more information on this answer, please see the section on Organ and Tissue Donation.

3. Answer: D

A pretransplantation crossmatch test is the final immunologic screening step that utilizes a potential donor's lymphocytes as target cells for the patient's serum. ABO matching and crossmatching are the most common tests performed before renal, cardiac, lung, and pancreas transplantation, but ABO matching alone is performed for liver transplantation in most circumstances. For more information on this topic, please see section on Crossmatch.

4. Answer: B

Tacrolimus is a calcineurin inhibitor. It inhibits the expression of multiple genes involved in T-cell activation and proliferation, including IL-2 and other lymphokines. It can cause dose-dependent nephrotoxicity, hypertension, tremors, hyperkalemia, glucose intolerance, and alopecia. For more information on this topic, please see section on Pharmacologic Agents.

5. Answer: B

The MELD-Na score is a numerical scale ranging from 6 to 40 that is used to prioritize patients with

cirrhosis on the waiting list for a liver transplantation. MELD-Na is calculated using the patient's serum bilirubin, international normalized ratio, creatinine, and sodium. For more information on this topic, please see section on Liver Transplantation.

Surgical Oncology: Malignant Diseases of the Skin and Soft Tissue

James M. Nottingham, Nancy L. Gantt, and Michael Hulme

SURGICAL ONCOLOGY

Cancer is a diverse group of diseases collectively characterized by an unregulated proliferation of undifferentiated cells that invade local tissue and may spread or metastasize to other parts of the body.

Epidemiology

One in four deaths in the United States is caused by cancer, second only to deaths from heart disease. In 2018, approximately 1,735,350 new cancer cases and 609,640 cancer deaths are projected in the United States. Although the absolute number of patients with cancer is increasing, the death rate from cancer is decreasing and has been since the early 1990s. Although the types and incidence of cancer differ in men and women, it is the leading cause of death before age 65 in both sexes. Statistics on the incidence of and mortality from cancer are available at <https://www.cancer.org/research/cancer-facts-statistics/all-cancer-facts-figures/cancer-facts-figures-2018.html>.

Cancer Biology

According to a model proposed by Hanahan and Weinberg, malignant transformation is the result of cells acquiring four functional capabilities: (1) the ability for self-sufficient growth, (2) an insensitivity to antigrowth signals, (3) the ability to evade apoptosis (programmed cell death), and (4) the capacity of limitless replication. Two other functional capabilities acquired by cancer cells include sustained angiogenesis and tissue invasion, but these changes occur not only within the cancer cell itself but also in its interaction and relationship with other elements.

Etiology of Cancer

Most cancers are caused by a complex combination of exogenous and/or endogenous factors (Table 22-1) rather than by a single physical, chemical, or biological factor.

TABLE 22-1 Etiologic Factors Associated with Cancers

Etiologic Factor	Cancer
Exogenous Factors	
<i>Physical</i>	
Ultraviolet light	Basal cell carcinoma, malignant melanoma
Ionizing radiation	Skin cancers, leukemia
<i>Chemical</i>	
Benzene	Leukemia
β Naphthylamine	Bladder cancer
Vinyl chloride	Angiosarcoma of the liver
Asbestos	Mesothelioma
Tar	Squamous cell carcinoma
Tobacco smoke	Lung cancer
<i>Viral</i>	
HBV	Hepatocellular carcinoma
EBV	Burkitt's lymphoma, nasopharyngeal carcinoma, Hodgkin's disease, lymphomas
HPV	Cervical cancer, skin cancer, oropharyngeal cancer
HTLV-1	ATL
HCV	HCC
HHV-8 KSHV	KS, PEL, Castleman's disease
SV 40	Brain, bone, mesothelioma
<i>Parasitic</i>	
<i>Schistosoma hematobium</i>	Bladder cancer
<i>Opisthorchis sinensis</i>	Carcinoma pancreas, carcinoma bile ducts
<i>Dietary carcinogens</i>	
Aflatoxins	Esophageal cancer
Smoked foods	Stomach cancer
Alcohol	Oropharyngeal cancer, esophageal cancer
<i>Chronic irritation</i>	
Chronic dermatitis	Marjolin's ulcer (squamous cell carcinoma)
Endogenous Factors	
<i>Hormones</i>	
Estrogen	Breast, endometrium, ovary
Testosterone	Testis, prostate
<i>Immunity</i>	

Bone marrow or solid organ transplantation	Hodgkin's disease. KS, skin, oropharynx, bone
HIV and AIDS	KS, non-Hodgkin's lymphoma, invasive cervical cancer
<i>Genetic</i>	
Rb gene	Childhood retinoblastoma
WT gene	Nephroblastoma
FAP gene	Colon carcinoma
BRCA1 and BRCA2 gene	Breast, ovarian, colon, prostate, pancreatic cancers
MEN-1	Pancreatic islet cell cancer, parathyroid hyperplasia, pituitary adenoma
RET gene	Medullary thyroid cancer, pheochromocytoma, parathyroid hyperplasia
Mutations of p53	Li-Fraumeni syndrome
Autosomal recessive	Turcot syndrome

ATL, adult T-cell leukemia/lymphoma; BRCA, breast cancer; EBV, Epstein-Barr virus; FAP, familial adenomatous polyposis; HBV, hepatitis B virus; HCC, hepatocellular carcinoma; HCV, hepatitis C virus; HHV, human herpes virus; HPV, human papilloma virus; HTLV, human T lymphotropic virus; KS, Kaposi's sarcoma; KSHV, Kaposi's sarcoma-associated herpesvirus; MEN, multiple endocrine neoplasia; PEL, primary effusion lymphoma; Rb, retinoblastoma; SV, simian virus; WT, Wilms' tumor.

Risk Assessment

Cancer risk assessment involves estimating a person's susceptibility for developing cancer. Genetic counseling is the process of helping people understand the consequences of an inherited risk for developing cancer. Estimating an individual's risk for developing cancer entails taking a detailed history about medical and environmental risk factors for cancer such as inflammatory bowel disease, hepatitis C, and radiation or chemical carcinogen exposure. Lifestyle risk factors such as smoking, diet, exercise, and alcohol intake are also considered. In addition, a thorough family history, including both maternal and paternal relatives, is an essential part of cancer risk assessment; patients may be referred for testing for hereditary cancer syndromes (i.e., genetic testing) on the basis of this information. Models or tools are available online to aid the clinician or genetics counselor in calculating an individual's risk of developing a particular type of cancer and determine whether genetic testing is indicated. One example, the Tyrer-Cuzick breast cancer risk assessment model calculates the risk of a woman developing breast cancer and the likelihood of having a *BRCA* genetic mutation. The model takes into account risk factors such as age, age at menarche and menopause, history of breast biopsy and pathologic findings, childbirth history, extended family history of breast/ovarian cancer, hormone replacement therapy use, Ashkenazi heritage, and body mass index.

Screening

Screening involves testing asymptomatic individuals who may be at higher risk for a particular medical condition to detect the condition early and hopefully improve outcomes.

Cancer screening is best performed in high-risk populations. The type of cancer that is being screened for should have (1) an asymptomatic phase of sufficient duration for the patient to benefit from any treatment, (2) the potential to produce significant morbidity and mortality if detected late, and finally, (3) an effective treatment method. The screening test should be sensitive, specific, reliable, cost-effective, and convenient.

National organizations, such as the American Cancer Society (see <https://www.cancer.org/healthy/find-cancer-early/cancer-screening-guidelines.html>) and the U.S. Preventative Services Task Force (see <https://www.uspreventiveservicestaskforce.org>), have their own guidelines that are continually being updated as new evidence accrues. Examples of some of the available screening tests and suggested intervals are listed in Table 22-2. All screening for cancer should take place in the context of a discussion between the patient and the physician as to the benefits and risks of being screened.

TABLE 22-2 Cancer Screening Recommendations

Cancer Site	Screening Modality
Breast	Mammogram: 40–44 y—option for screening 45–54 y—q1–2y imaging >54 y—q2y, as long as healthy/expected to live 10 y With FHx, yearly 10 y prior to age first-degree relative diagnosed Breast MRI: in high-risk patients
Colon	At 50 y: colonoscopy: q10y Earlier if strong family history (1 first-degree relative <60 y or 2 of any age) OR CT colonography (virtual colonoscopy) ^a q5y OR Flexible sigmoidoscopy ^a q5y OR Double contrast barium enema ^a q5y OR FOBT ^a yearly OR FIT ^a yearly OR Stool DNA test ^a q3y
Prostate	PSA: Discussion of screening at age >50 y OR 45 y if African-American or with first-degree relative with prostate cancer <65 y
Cervical	PAP smear q3y ages 21–29 y OR q5y 30–65 y PAP plus HPV testing >65 y, normal past exams, can stop screening
Lung	LDCT: Consider screening if 55–74 y, in good health, 30 pack-year history, AND still smoking or quit within 15 y

^aIf test positive, colonoscopy must be done.

CT, computed tomography; DNA, deoxyribonucleic acid; FIT, fecal immunochemical test; FOBT, fecal occult blood test; HPV, human papilloma virus; LDCT, low-dose CT; MRI, magnetic resonance imaging; PSA, prostate-specific antigen.

Diagnosis

Biopsy

All cancer treatment is dependent upon an accurate diagnosis. Several biopsy methods are available to obtain an accurate diagnosis for solid tumors, including fine-needle aspiration biopsy (FNAB) and core-needle, excisional, and incisional biopsies, with cancer type dictating which methods are used. Imaging techniques, such as ultrasonography or computed tomography (CT), can direct the biopsy (i.e., image-guided biopsy) to improve accuracy and minimize patient morbidity.

FNAB consists of removing cells from a suspicious mass using a small-diameter needle, 23 to 25 G. After the cells are aspirated, they are stained for cytologic examination. FNAB is a safe, minor procedure; its

accuracy depends on an experienced cytopathologist. FNAB has a higher false-negative rate (i.e., negative result when cancer is present) than core-needle, excisional, and incisional biopsy methods. Further, FNAB does not permit accurate grading (i.e., degree of differentiation) of the cancer because it does not show the tissue architecture. FNAB is used in the diagnosis of thyroid nodules, enlarged lymph nodes, lung nodules, and other nodules.

Core-needle biopsy is removal of tissue from a suspicious mass using a larger needle, generally 12 to 14 G. It is used for prostate, breast, liver, and other masses. This biopsy method provides more histologic information than FNAB because it involves removal of tissue rather than simply cells. Core biopsy also allows the assessment of biomarkers, such as estrogen and progesterone receptors in breast cancer. In addition, factors such as human papilloma virus (HPV) infection in head and neck cancer can be identified. The possibility of diagnostic errors with core-needle biopsy is much lower than with FNAB.

Excisional biopsy refers to the complete removal of a lesion, whereas incisional biopsy refers to the partial removal of a lesion. The size, location, and surgical treatment plan all influence the decision to perform excisional versus incisional biopsy. Decisions to perform these types of biopsies should be made with multidisciplinary input. The selection of an inappropriate biopsy method can compromise subsequent definitive surgical therapy. As a general rule, the least invasive biopsy method that minimizes disruption of surrounding tissue and provides the most accurate diagnosis is optimal to facilitate definitive surgical resection.

Laboratory Evaluations

Laboratory evaluations for patients undergoing a diagnostic workup for cancer may include a complete blood count, electrolyte counts, liver function tests, and tumor markers, depending on the type of cancer. The frequently updated National Comprehensive Cancer Network (NCCN; <https://www.nccn.org/>) guidelines provide recommendations for the workup of documented malignancies.

Imaging Techniques

Imaging techniques to further establish a diagnosis and assist in staging include ultrasonography, plain radiographs, contrast examination of the gastrointestinal (GI) or genitourinary tracts, CT, CT colonography and virtual colonoscopy, magnetic resonance imaging (MRI), dynamic enhanced MRI (DEMRI), and positron emission tomography (PET).

Sampling Techniques

More invasive diagnostic methods include upper and lower GI tract endoscopy and endoscopic retrograde cholangiopancreatography. Laparoscopy, thoracoscopy, and mediastinoscopy may be performed as well depending upon the type and location of the tumor.

Additional Aids to Diagnosis

Newer aids to diagnosis include gene expression profiling, which is the measurement of the activity of thousands of genes at once to give a picture of cellular function. It can be used, for example, to differentiate between benign and malignant thyroid lesions. Measurement of the frequency of occurrence of cancer-specific genes can also provide predictive and prognostic information to patients and guidance for oncologists.

Staging and Grading

Staging involves assigning cancers into various groups on the basis of features of the primary tumor and the presence or absence of regional or distant spread of the primary tumor. This grouping aids clinicians in predicting prognosis and in determining the correct treatment. The most widely used staging system for cancer is the American Joint Committee on Cancer (AJCC) Tumor, Node, Metastasis (TNM) staging system. (See <https://www.cancer.gov/about-cancer/diagnosis-staging/staging>.)

Staging for some cancers involves histologic grading of the primary tumor into three grades: grade 1 = well differentiated (low grade), grade 2 = moderately differentiated (intermediate grade), and grade 3 = poorly differentiated/anaplastic (high grade). In addition, in the eighth edition of the AJCC's staging system, biomarkers are being used to further define tumor stage.

Tumor markers are substances that are produced by tumors or by the body in response to the tumor. Tumor marker secretion helps in diagnosis, staging, assessing response to treatment, and detecting tumor recurrence. Tumor markers may be classified into three broad categories, proteins, genetic mutations, and epigenetic changes. Protein tumor markers may be enzymes, hormones, or oncofetal antigens (Table 22-3).

TABLE 22-3 Tumor Markers

Tumor Marker	Cancer
Carcinoembryonic antigen	Cancer of the colon and rectum
AFP	Hepatocellular carcinoma
Carbohydrate antigen 19-9	Pancreatic cancer
Prostate-specific antigen	Prostate cancer (only tissue specific)
Carbohydrate antigen 125	Ovarian cancer
AFP and hCG	Testicular germ cell cancers
AFP	90%–95% of yolk sac tumors 20% of teratomas 10% of embryonal carcinomas
hCG	90% of choriocarcinomas
Calcitonin	Medullary thyroid cancer

AFP, α -fetoprotein; hCG, human chorionic gonadotropin.

Management

Contemporary cancer management requires a multimodal treatment approach often involving surgery, chemotherapy, and radiation. Physicians from each discipline (surgery, medicine, and radiation oncology) must have a working knowledge of each other's specialty. Outcomes are optimized when representatives from all involved disciplines meet and discuss treatment plans for patients with cancer at multidisciplinary tumor boards. Teamwork, communication, and utilization of national standards for cancer care are essential.

Role of Surgery

Surgery is the oldest form of cancer therapy, and for many centuries, it was the only form. The introduction of antisepsis and anesthesia permitted safer, less painful cancer operations. The current roles of surgery in the management of cancer can be categorized as risk reducing, diagnostic, curative, or palliative. An improved understanding of tumor biology, advances in imaging and surgical techniques, together with evidence-based data from mature clinical trials, have all produced a shift from radical resections to less morbid procedures for many solid tumors.

Prophylactic or risk-reduction surgery is increasingly being employed to remove tissue or organs at increased risk for the subsequent development of cancer. For some procedures, such as mastectomy, the term risk-reduction is preferred over prophylactic surgery; the operation significantly reduces but does not eliminate the risk of breast cancer because some breast tissue is always left behind. The patient must be counseled regarding this continuing risk. Other conditions where risk-reduction surgery is being utilized include total gastrectomy in patients who have inherited a *CDH1* gene mutation, thyroidectomy in patients with multiple endocrine neoplasia 2 (MEN-2) syndrome, and colectomy in patients with familial polyposis or ulcerative colitis.

Surgeons are frequently asked to obtain tissue to provide a prompt and accurate diagnosis of cancer. Following diagnosis, surgeons may perform any number of staging procedures, such as laparoscopy for gastric and pancreatic cancers and mediastinoscopy for lung cancer.

Surgery with curative intent varies with the type of cancer but generally consists of en bloc resection of the primary tumor. En bloc resection refers to removal of the entire tumor and any adjacent structures or organs that are involved with the tumor in an effort to obtain tumor-free margins and minimize the risk of local recurrence. An adequately performed en bloc resection also incorporates any previous biopsy incisions and does not violate the primary tumor or tissue immediately adjacent to tumor. In general, more aggressive, poorly differentiated cancers necessitate a wider margin of resection. Definitive operations for esophageal, gastric, pancreatic, and colorectal cancer may require en bloc removal of the contiguous regional lymph nodes (lymphadenectomy) in addition to removal of the primary tumor. In the absence of clinically positive lymph nodes, sentinel lymph node (SLN) biopsy can be performed for breast cancer and melanoma, sparing node-negative patients the morbidity of a lymph node dissection.

Metastasectomy, surgical therapy of metastatic disease, is appropriate treatment in select patients. Important factors in determining the value of metastasectomy include the disease-free interval (elapsed time from initial treatment to recurrence), the organ(s) of involvement, and the ability to render the patient tumor-free with an acceptable morbidity and mortality. Examples where surgical resection of metastatic disease can be effective include resection of hepatic metastases from colorectal cancer and pulmonary metastases from soft tissue sarcoma.

Surgeons are increasingly asked to perform palliative (i.e., noncurative) operations on cancer patients to improve quality of life. Examples of palliative operations include cytoreductive surgery to debulk tumors and procedures to alleviate pain, control hemorrhage, relieve obstruction, repair a perforated viscus, or provide nutritional support. Surgeons may also be asked to perform vascular access procedures to facilitate the delivery of chemotherapy.

Chemotherapy

As antineoplastic drugs become more effective, more cancer patients are receiving chemotherapy as part of their treatment. Chemotherapy can be delivered in primary, adjuvant, and neoadjuvant settings. Primary chemotherapy refers to the delivery of chemotherapy alone without any additional therapies such as surgery or radiation. Primary chemotherapy is used in hematologic malignancies such as leukemia and lymphoma. Chemotherapy is frequently administered in an adjuvant fashion to patients who have undergone surgery with curative intent but are at high risk for relapse, such as node-positive breast cancer. Neoadjuvant chemotherapy is given to patients prior to surgery to “downsize” their tumor to either allow a less radical operation or obtain clear resection margins. Chemotherapy can also be given locally or regionally to a tumor or the organ containing the tumor to achieve much higher drug concentrations than can be delivered systemically. Examples of regional chemotherapy include intraperitoneal chemotherapy for some GI tract and ovarian tumors, isolated limb perfusion for extremity melanoma and sarcoma, and isolated hepatic artery infusion for the management of hepatic metastases from colorectal cancer.

Hormonal Therapy

The growth of some cancers, such as breast and prostate cancer, is dependent on sex hormones. Therefore, reductions in circulating hormone levels either by removal of the organs producing these hormones or by the use of agents to block or antagonize a particular hormone can be useful in treating hormone-dependent cancers.

In prostate cancer, hormonal interventions include orchiectomy or the administration of stilbestrol (a synthetic estrogen), luteinizing-hormone-releasing hormone (LHRH) analogues (gonadorelins), or antiandrogen drugs (cyproterone or flutamide). In breast cancer, interventions include oophorectomy or the administration of tamoxifen (antiestrogen), progestogens (megestrol), LHRH (gonadorelin) antagonists, or aromatase inhibitors.

Radiation Therapy

Radiation has been used in medicine for over a century since the discovery of x-rays by Wilhelm Roentgen in 1895. Pioneering primary research and preclinical work in the use of radioactive isotopes was performed by Nobel Prize winner Marie Curie in 1898. Ever since these pioneering efforts were made, ionizing radiation (both from external sources, called “teletherapy,” and implanted sources, called “brachytherapy”) is now extensively used as one component of multidisciplinary cancer care. Radiation is typically delivered in multiple doses (1 to 44) or “fractions” and may be used as the primary treatment of radiosensitive tumors, such as seminoma and localized Hodgkin’s disease. Radiation therapy is usually used as an adjuvant to other cancer therapies. Some chemotherapeutic agents, such as cisplatin and 5-fluorouracil, can serve as radio-sensitizers. In some instances, radiation therapy is preferred over surgery as a cancer treatment when organ or tissue preservation is desired, such as in laryngeal cancer, oropharyngeal cancer (particularly that which is HPV+), and basal cell carcinoma of the face. In other clinical situations, such as lumpectomy to treat breast cancer, adjuvant external-beam radiation is utilized after surgery to reduce the risk of local recurrence. There is growing evidence that in the modern era, reductions in local recurrence risk may also increase disease-specific and overall survival.

Radiotherapy may be delivered using several techniques, including teletherapy and brachytherapy as noted earlier, or even with systemic radioisotope therapy. External-beam radiotherapy is delivered with an external

source and is the most commonly used form of radiation for the treatment of cancer worldwide. The most typical radiation source is the linear accelerator (LINAC), which uses relativistic electrons and high-density material to produce megavoltage-level photons. In contrast, brachytherapy is delivered with the radiation sources near or within the target tissue. Brachytherapy is used to treat cervical, breast, prostate, and other cancers and may be combined with external-beam radiation therapy, depending on the clinical situation. Advances in imaging techniques have improved the targeting of radiation such that tumors can be treated with less toxicity to surrounding normal tissues. Iodine¹³¹, a radioisotope, is used for the systemic treatment of thyroid cancer and has historically been the most common systemic radioisotope used in the clinical setting. Stereotactic radiation is a specialized, highly focused type of external-beam radiation therapy in which the tumor is precisely targeted using detailed imaging scans combined with motion management (of both the patient and the tumor itself). Stereotactic radiation has historically been used to treat only brain and spinal cord tumors; however, recent advances in both technique and evidence have brought stereotactic radiation to the forefront of management in various organ systems.

The molecular mechanism of radiotherapy involves both direct and indirect action upon the DNA with resultant changes injurious to the genetic framework that promotes either apoptotic or karyorrhexis cascades. Typically, the bulk of the DNA damage results from indirect actions, wherein free radical particles produced by ionizing radiation cause irreparable DNA damage. Direct action is more typical of very high-energy therapeutic photons or other types of charged particle teletherapy and causes DNA strand breaks without a free radical intermediary. Although both cancer cells and normal cells are affected, most of the normal cells recover and continue to function. Complications of radiation therapy include lethargy, skin rashes, desquamation, nausea, vomiting, anorexia, urinary frequency, mouth dryness, impaired blood supply, and delayed healing.

Photodynamic Therapy

Photodynamic therapy (PDT) is a cancer treatment that uses a photosensitizer drug and a light source to promote free radical formation to destroy sensitized cells. The singlet oxygen that is created destroys cells directly or by destroying nearby blood vessels and may activate the immune system to attack the affected tumor cells. PDT is currently used to relieve the symptoms of esophageal cancer and non-small cell lung cancer and to treat precancerous mucosal lesions in Barrett's esophagus. It is also used to treat nonmelanotic skin cancers and premalignant skin lesions such as actinic keratosis.

Targeted, Biologic, and Evolving Cancer Therapies

Tremendous progress has been made in our basic understanding of cancer, and research advances continue to translate into improvements in cancer management. Targeted therapy uses drugs or other agents that block the growth and spread of cancer by interfering with specific molecules involved in tumor growth. Such agents can inhibit growth factor receptors, intracellular signal transduction, or the cell cycle. The most widely used is a monoclonal antibody, Herceptin (trastuzumab), which targets the overexpressed HER-2 growth factor receptor on some breast cancer cells.

Cancer immunotherapy uses substances to either activate or inhibit the patient's own immune system to fight cancer. Immunotherapy may be active or passive, specific or nonspecific. Bacillus Calmette-Guerin is an active nonspecific stimulant of the immune system used for superficial bladder cancer, whereas specific active

immunotherapy includes vaccines derived from tumor cells or antigen-presenting cells. Passive immunotherapy is conferred by cytokines, such as interferon (INF), which enhance a patient's antitumor response by activating white blood cells such as natural killer cells and dendritic cells. INF- α is utilized as immunotherapy in the treatment of melanoma, Kaposi sarcoma, and several hematologic cancers.

Gene therapy attempts to alter the genetic program of cancer cells by introducing DNA or RNA into living cells. Many strategies are under investigation, including replacing an altered tumor suppressor gene such as *TP53* or introducing genetic material to block tumor oncogene expression.

Prevention

Cancer prevention can be primary (in otherwise healthy persons), secondary (in those who have premalignant conditions), or tertiary (avoiding second malignancies in those cured of their original disease). National organizations such as the American Cancer Society have established recommendations for lifestyle changes that reduce an individual's risk of developing cancer. Research in chemoprevention in high-risk individuals is ongoing and current options include tamoxifen to prevent breast cancer, nicotinamide (vitamin B₃) for the prevention of nonmelanotic skin cancers, and 13-cis-retinoic acid to reverse leukoplakia. Prevention can also be achieved surgically for those patients found to be at increased risk genetically or once found to harbor premalignant lesions, as discussed earlier. Guidelines for the long-term follow-up of patients with cancer are outlined in the NCCN guidelines.

MALIGNANT DISEASES OF THE SKIN

The skin is the largest organ in the human body, and skin cancer is the most common malignant tumor. There are over 1 million new cases of skin cancer annually in the United States, accounting for approximately 35% to 40% of all new cancers. Cutaneous malignancies are typically divided into two broad categories: melanoma and nonmelanoma skin cancers. Most skin cancers arise in the outermost layer of the skin, the epidermis, and consequently they are visible at an early, highly curable stage. Therefore, all physicians must recognize the early signs and symptoms of skin cancer, and they should also be familiar with the preferred diagnostic methods.

Basal Cell and Squamous Cell Carcinoma

Convincing evidence exists that ultraviolet (UV) radiation causes skin cancer. Skin cancer is more common in fair-skinned, sun-sensitive individuals and on sun-exposed parts of the body. The incidence of skin cancer is also higher as solar radiation increases at higher elevations and decreasing latitudes. In addition, those individuals who are subject to occupational (e.g., farmers or fishermen) or recreational (e.g., sun-bathers) sun exposure have a higher incidence of skin cancer.

UV light is electromagnetic radiation with a wavelength in the range 290 to 400 nm. Sunlight consists of two main types of UV radiation, UVA and UVB, both of which contribute to freckling, skin wrinkling, and the development of skin cancer. UVB radiation (290 to 320 nm) has more energy than UVA radiation and it causes the most skin damage. UVA radiation (320 to 400 nm) is the light used in tanning booths and is less powerful than UVB; however, UVA penetrates deeper into the skin. The cumulative effect of solar radiation

causes irreversible skin damage, and overexposure to UV radiation may cause skin cancer via direct or indirect damage to DNA with point mutations in the p53 tumor suppressor gene. Skin cancers are often seen in association with other solar radiation–induced skin damage, including wrinkling, telangiectasias (dilated blood vessels), actinic keratosis (erythematous, rough-surfaced lesions), and solar elastosis (yellow papules). Because exposure to the sun is modifiable behavior, there is an opportunity for the primary prevention of skin cancer by educating patients about the hazards of sun exposure and tanning beds and their contribution to increasing rates of skin cancers.

Basal cell carcinoma (BCC) and squamous cell carcinoma (SCC) account for about 70% and 25%, respectively, of nonmelanoma skin cancers. The incidence of nonmelanoma skin cancer increases with age, with most patients being older than 65 years of age at the time of diagnosis, which is likely due to lifetime cumulative exposure to UV radiation. There is a 3:1 predominance of these tumors in men, attributed partially to greater outdoor employment. Fortunately, the cure rate for nonmelanoma skin cancers is high when they are recognized and biopsied early. Delayed diagnosis of skin cancer requires wider resections, with complex reconstructions producing greater cosmetic and functional deformities (Figures 22-1 and 22-2). Furthermore, although BCCs rarely metastasize, large, poorly differentiated SCCs can spread locally, regionally, and distantly. SCCs most commonly spread to the regional lymphatic basin and less commonly to distant sites such as the lungs and liver. Despite early detection efforts, approximately 2,000 individuals die from nonmelanoma skin cancers annually.



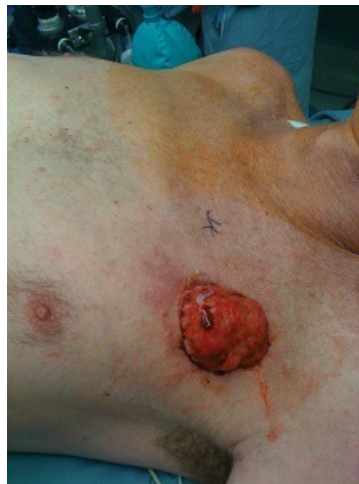

Figure 22-1 Large, neglected basal cell carcinoma of the left chest in an elderly man. The deep margin of the tumor involved the pectoralis major muscle.



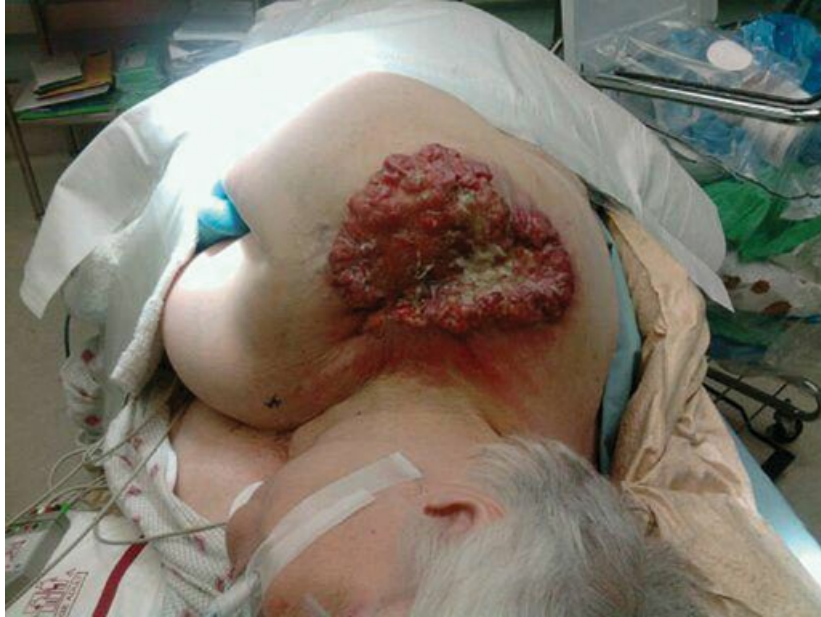

Figure 22-2 Large, neglected basal cell carcinoma of the right shoulder in an elderly woman. The lesion involved a significant amount of skin and the deep margin of the tumor involved the deltoid and trapezius muscles.



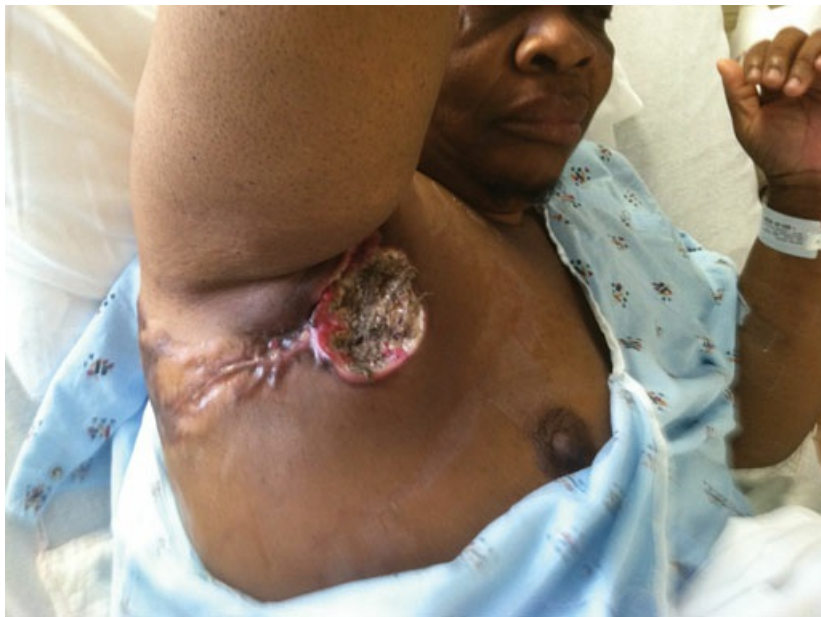

Figure 22-3 Squamous cell cancer arising in an area of long-standing hidradenitis suppurativa in the axilla.



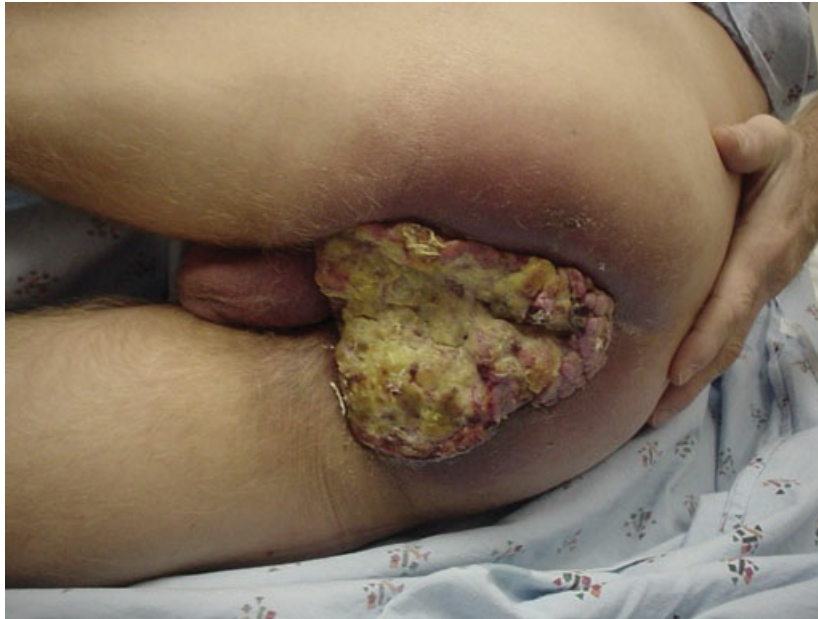

Figure 22-4 Verrucous squamous cell cancer arising in a giant condyloma acuminatum in the anogenital area (Buschke-Löwenstein tumor).

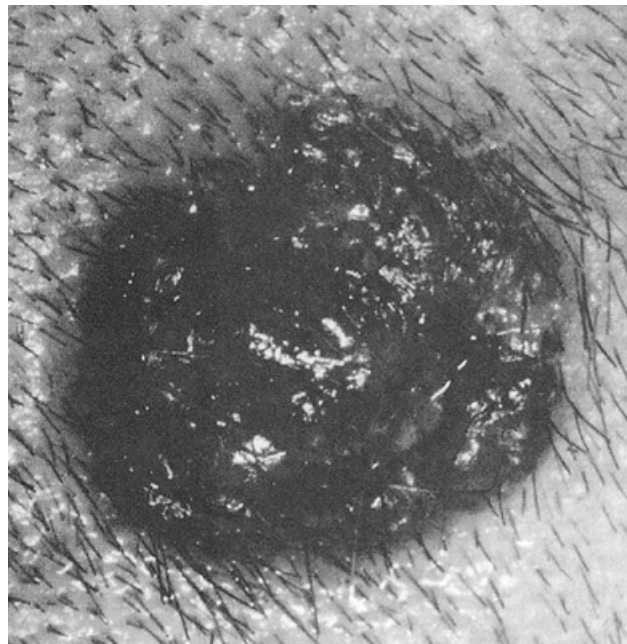

Figure 22-5 Nodular basal cell carcinoma arising on the face.

Prolonged chemical exposure is also implicated in the development of skin cancer. Sir Percivall Pott, an English surgeon, demonstrated the relationship between exposure to soot and carcinoma of the skin of the scrotum in chimney sweeps. Other examples include arsenic, paraffin oil, creosote, pitch, fuel oil, coal, and psoralens with UVA photochemotherapy. Cigarette smoking is also associated with SCC of the lip, mouth, and nonmucosal skin.

Skin cancer can also arise in areas of chronic inflammation such as burns, scars, ulcers, and sinus tracts (e.g. at the site of a chronic osteomyelitis infection, chronic pilonidal sinus, hidradenitis suppurativa). SCC

arising in a chronic nonhealing wound is referred to as a Marjolin's ulcer. Skin cancers that develop in chronic wounds are aggressive and have an increased risk of local recurrence, distant spread, and poor outcome. Any chronic wound that fails to heal or undergoes a recent change should be biopsied (Figure 22-3).

Viral infections also play a role in the development of some skin cancers. HPV is the virus that can cause condyloma acuminata or genital warts. In 1925, Buschke and Löwenstein first described a large, cauliflower-like, verrucous cancer that develops in a giant condyloma acuminata (Figure 22-4). HPV type 6 or 11 is regularly found in association with this aggressive tumor. Risk factors for these tumors include immunosuppression, chronic irritation, and poor personal hygiene in the anogenital area. Large cauliflower-like genital warts should be biopsied in multiple areas to determine whether SCC is present. Patients with giant condyloma acuminata and multiple fistulous tracts, purulent discharge, or involvement of the anal sphincter may require a colostomy to prevent fecal soilage. The definitive treatment for giant condyloma acuminata is radical surgical excision often requiring tissue flap reconstruction, but despite radical surgery, there is still a high rate of local failure.

Genetic and ethnic factors play an important predisposing role in the development of SCC and BCC. Caucasians with light hair and blue eyes are at greater risk than those populations with darker skin pigmentation. The increased melanin in ethnic groups with darker skin pigmentation may afford protection against the damage caused by solar radiation. Chronically immunosuppressed individuals, such as patients who have undergone solid organ transplantation, have HIV, or who are long-term steroid users are at increased risk for more aggressive cancers. Therefore, sun-protective measures are extremely important in this high-risk group of patients.

Although less commonly used today for benign conditions, therapeutic radiation is another physical agent that is responsible for the development of malignant skin tumors, usually SCC. This phenomenon is particularly true for dentists and physicians who used x-ray equipment without appropriate protection and in patients who received radiation treatment for benign skin conditions such as acne.

Basal Cell Carcinoma

Clinical and Histopathologic Characteristics

BCC arises from the basal layer of the epidermis and its appendages such as hair follicles and sebaceous glands. These cancers typically grow slowly and almost never metastasize. Untreated, they can produce considerable morbidity through local invasion and destruction of surrounding normal tissue. These cancers spread microscopically a significant distance beyond the grossly visible tumor. Histologically, BCC consists of masses of darkly stained tumor cells that grow from the basal layer of epithelium into the dermis and subcutaneous tissue. BCC causes no pain or discomfort, and the patient may defer seeking medical attention until the lesion is well advanced. Alternatively, the patient may first seek care because of troublesome bleeding from the tumor when it is traumatized, such as by shaving. Approximately 70% of BCCs occur on the face secondary to sun exposure. The clinical presentation of BCC is divided into three main groups: nodular, superficial, and morpheaform.

Nodular BCC is the most common type and generally appears on the face as a smooth, dome-shaped, round, waxy, or pearly papule (Figure 22-5). Nodular BCC is slow growing and it may take as long as 1 year to double in size. Nodular BCC may have telangiectasias or small dilated blood vessels on the surface that

bleed when traumatized. As the tumor outgrows its blood supply, the center of the lesion undergoes necrosis, forming an ulcer with the potential to invade deeply into adjacent structures (rodent ulcer). Pigmented BCC contains melanocytes that give it a dark brown or a blue-black color and may be confused with melanoma.

Approximately 30% of BCCs are the superficial subtype, and they occur more frequently on the trunk. Superficial BCCs frequently present as a shiny, scaly papule, or erythematous patch that may be atrophic in the center. These tumors may also appear multicentric with areas of normal-appearing skin between areas of involved skin.

Morpheaform or sclerosing BCC accounts for approximately 5% to 10% of BCC. It typically appears as a smooth, indurated, yellow plaque with ill-defined borders. The overlying skin may remain intact, leading to a delay in diagnosis. The skin looks shiny and taut because the tumor causes an intense fibroblastic response that gives it a scar-like appearance. The true margin of this form of BCC is difficult to determine because the tumor cells invade normal tissue well beyond the visible margins. Therefore, sclerosing BCC should be treated with a wide excision with careful attention to the margins.

Treatment

Excision is the preferred management for BCC. The surgical goal is complete removal of the tumor with minimal functional deformity and optimal cosmetic outcome. The NCCN guidelines recommend a 4-mm margin for low-risk tumors (size <2 cm, well-defined borders, no immunosuppression, no prior radiation therapy, nodular or superficial subtypes, and no perineural invasion). A wider margin is recommended for high-risk BCCs. Cryotherapy (freezing the tumor) or electrodesiccation and curettage (using a sharp spoon-like instrument or curette with electrocautery) can be used to treat small BCCs (≤ 0.5 cm), but no histology or margin status is then available. Both methods are fast and cost-effective and can be performed in an office setting with local anesthesia. Both treatments take several weeks to heal and may result in hypopigmentation and scarring. Moh's micrographic surgical technique may be used to remove BCCs that arise or recur in cosmetically sensitive areas, such as the face, where there is a need to preserve normal tissue and cosmesis. This technique consists of carefully labeling and orienting the specimens at the time of excision (e.g., superior margin, anterior) and creating a diagram (Moh's map) of the position of the specimen in relation to the surrounding structures. A pathologist then carefully examines frozen sections to determine proximity of the tumor to the resection margin. Additional tissue is sent for frozen-section examination until tumor-free margins are achieved. When the margins are determined to be clear of tumor, the surgical wound is either closed primarily, skin-grafted, covered with a tissue flap, or dressed in anticipation of secondary definitive wound coverage. This careful, stepwise excision with immediate pathologic assessment of margins ensures that all margins are free of residual tumor and preserves normal skin.

Topical chemotherapy using 5-fluorouracil (5-FU, Efudex) cream can be useful in patients with too many superficial BCCs to excise or in patients with extensive skin damage. The treatment requires application of a lotion or cream once or twice per day for approximately 1 month. The dosage is adjusted (1%, 2%, or 5% 5-FU concentration) to achieve moderate erythema. The inflammatory reaction and erythema causes some patients to discontinue treatment.

Finally, radiation therapy is a treatment option for elderly patients with BCC who are not surgical candidates. As with other ablative therapies, primary radiation therapy permits no histologic assessment of the

tumor or margins.

Prognosis

Surgical excision cures most patients with BCC; however, incomplete excision can result in recurrence at the site of tumor removal. Approximately 20% of patients who have a single BCC develop a new primary lesion within 1 year, whereas patients with multiple tumors have a 40% risk of developing a second BCC within 1 year. Therefore, long-term skin surveillance at 6-month to 1-year intervals is imperative after tumor resection in all patients with BCC. These patients must also be educated about the hazards of UV radiation and the importance of sun-safe behaviors.

Squamous Cell Carcinoma

Clinical and Histopathologic Characteristics

SCC arises from the keratinocytes of the epidermis. Unlike BCC, SCC has the potential for metastatic spread, and the risk of metastasis of SCC correlates with size and the grade (i.e., percentage of undifferentiated cells) of the lesion. The most common site of metastasis for SCC is the regional lymph nodes, whereas distant sites include the lung, liver, and brain. SCC most commonly presents as an ulcerated, erythematous nodule or erosion with indistinct borders (Figure 22-6). It is most commonly found on the lower lip and elsewhere in the head and neck as well as in other areas of sun-damaged skin. The tumor may arise *de novo* or from an area with preexisting skin damage, burn scars, chronic ulcers, osteomyelitic sinuses, or chronic granulomas. Multiple biopsies should be performed on any chronic nonhealing ulcer that is increasing in size and is not responding to appropriate therapy. SCC *in situ*, or Bowen's disease, is characterized by tumor cells that have not yet broken through the epidermal–dermal junction. Bowen's disease clinically resembles a red patch or crusting plaque and without treatment can progress to invasive SCC. The overall rate of metastasis for SCC is low (approximately 1%–2%). However, tumors that arise in burns, draining osteomyelitic sinuses, chronic ulcers, and Bowen's disease tend to metastasize more often than tumors that arise in sun-damaged skin.



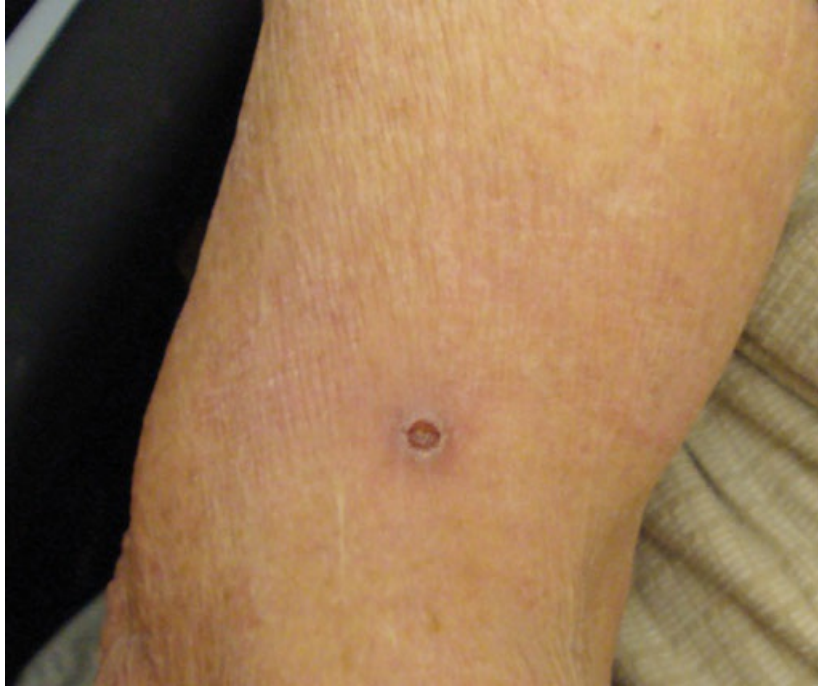

Figure 22-6 Squamous cell carcinoma of the arm with a nodular appearance and central ulceration.

Most SCCs appear clinically as an erythematous firm papule on normal or sun-damaged skin. SCC may initially be difficult to distinguish from a hyperkeratotic lesion, but as the tumor enlarges, it forms a nodule with central ulceration and a white or yellow necrotic base. Typically, SCC does not have the pearly, raised margins of BCC. SCCs often have crusts or scabs because of repetitive trauma and bleeding. As with BCC lesions, SCC lesions may enlarge and destroy adjacent normal tissue.

Microscopically, the tumors are irregular nests of epidermal cells that infiltrate the dermis to varying depths and show varying degrees of differentiation. The more differentiated the tumor is, the greater is the number of epithelial pearls (keratinous material) seen in the depths of the tumor.

Treatment

Surgical excision is the preferred treatment for SCC. The recommended margin of resection is 4 to 6 mm, and the same criteria apply for closure of the defect resulting from excision of SCC as with BCC. However, because SCC has the potential to spread via lymphatics, regional lymph node basins need to be assessed. In patients with nonpalpable nodes, a sentinel node biopsy is an option for patients with high-risk lesions such as those that are larger than 2.0 cm in diameter, are poorly differentiated, demonstrate perineural invasion, or are 2 mm or more in thickness. In patients who have palpable or image-detected nodal disease, a fine-needle aspiration (FNA) or core biopsy is performed. Patients with histologically proven lymph node metastases require lymph node dissection. Per NCCN guidelines, patients at high risk for local and regional recurrence may also benefit from adjuvant radiation therapy to the excision site and regional lymph node basins.

In addition to cryotherapy, electrodesiccation, and topical 5-FU, other nonsurgical treatments for SCC *in situ* include photodynamic therapy and the topical immune response modifier imiquimod. PDT uses porphyrins to produce tumor cell cytotoxicity after stimulation by light of a certain wavelength. Imiquimod takes advantage of the antitumor properties of immune cells and local cytokine production. Nonsurgical

therapies do not allow histologic analysis of margins and may require a high number of treatments to ensure complete removal of the lesion.

Prognosis

The prognosis for small SCCs is excellent, with a cure rate of 95%. In larger lesions that penetrate the subcutaneous tissue, however, the risk of nodal metastasis increases substantially and after lymph node involvement occurs, prognosis is poor. Two-thirds of patients with SCC that has penetrated into the subcutaneous tissue may ultimately die from metastatic disease. Thus, rigorous follow-up is recommended, which includes an examination every 6 months for local recurrence, evidence of regional nodal metastasis, or new lesions.

Merkel Cell Carcinoma

Merkel cell carcinoma (MCC) is a tumor that is becoming more prevalent. MCC tends to manifest in Caucasians from 60 to 80 years of age and usually arises as a small, firm, painless nodule that varies in size from 0.5 to 5 cm. More than half arise in the sun-exposed areas of the body, but about 12% may be metastatic without a known primary site. The major cause is the Merkel cell polyomavirus, which is integrated into a monoclonal pattern. The diagnosis should be suspected with the clinical presentation, and confirmatory biopsy should be performed. MCCs are aggressive, spreading hematogenously to the liver, brain, lungs, and bone, and any MCC greater than 1 cm in diameter should undergo SLN biopsy as well. Negative surgical margins should be the goal. Because MCCs are aggressive tumors, adjuvant radiation therapy reduces the rates for recurrence and increases survival. A newer chemotherapeutic agent, avelumab, may be beneficial as well.

Melanoma

Incidence and Etiology

The incidence of melanoma is increasing at an exponential rate (Figure 22-7). Over the last half of the twentieth century, diagnosis of melanoma has increased over 600%, whereas the death rate has risen over 160%. Although this increase in incidence may, in part, be the result of an increasing number of skin biopsies performed, it does not appear to be the result of more complete reporting or an alteration in the pathologic criteria for the diagnosis of melanoma. In fact, the incidence of melanoma may even be higher than the aforementioned rate because some melanomas are treated by destructive methods. Furthermore, many hospital-based tumor registries do not capture patients with melanoma diagnosed and treated elsewhere.

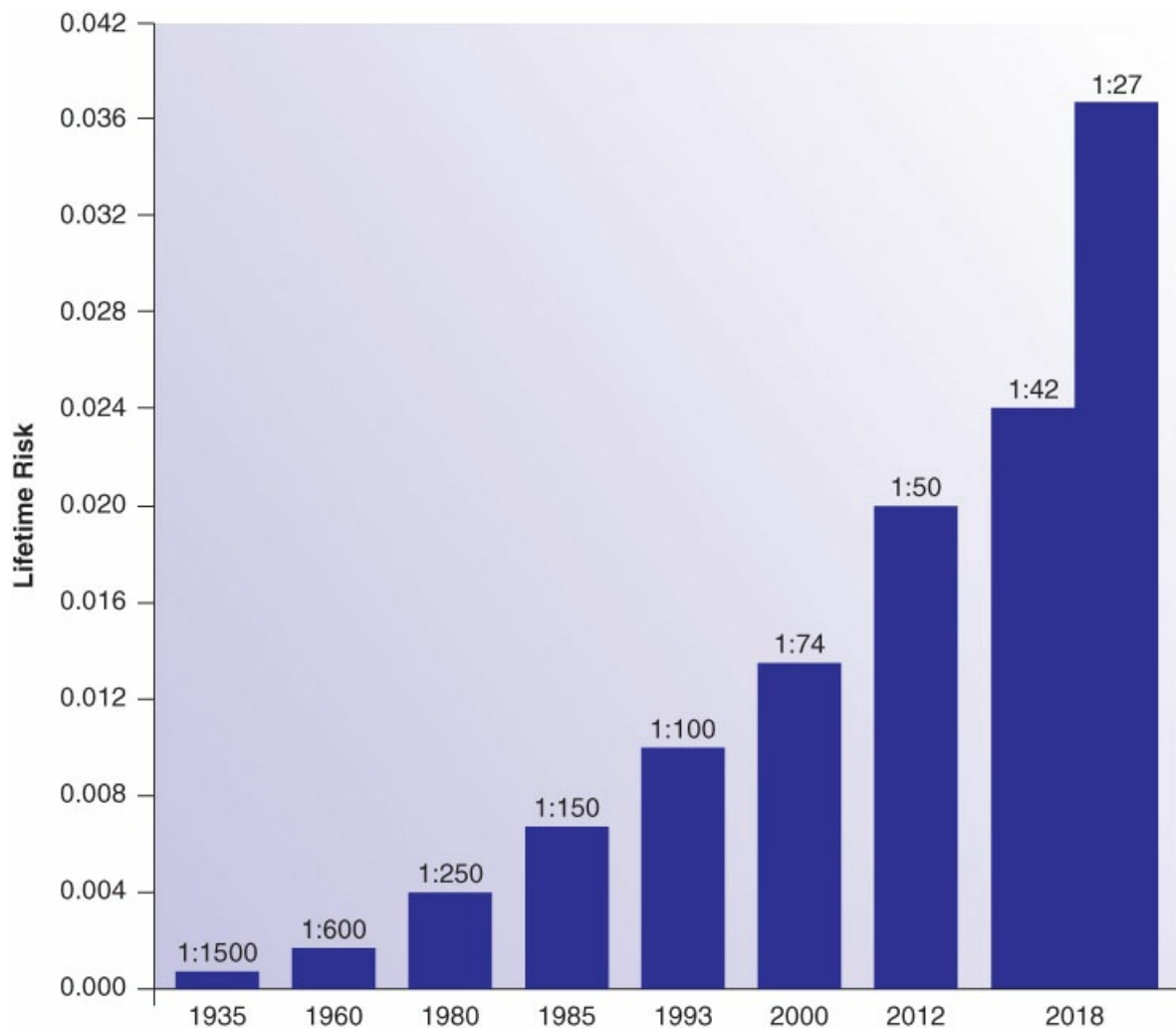

Figure 22-7 Graph illustrating the exponential increase in the lifetime risk of melanoma.

Although melanoma accounts only for 4% of cutaneous malignancies, it accounts for 80% of all deaths from skin cancer. There are an estimated 60,000 new cases of melanoma and 8,000 deaths from melanoma yearly in the United States. Currently, melanoma is the fifth most common cancer in men and the seventh most common in women, but it is the most common cancer in women of ages 20 to 29. The incidence of melanoma increases with age from 0.4 cases per 100,000 people aged 10 to 19 years to 35 cases per 100,000 people older than 80 years. In addition, the lifetime risk of developing melanoma is currently estimated to be 1 in 50.

UV radiation, usually from sunlight, is the primary cause of melanoma. The pattern, timing, and duration of exposure to UV radiation are all important in melanoma development. For example, melanoma caused by intense episodic exposure to sunlight in areas that are infrequently exposed to sunlight, such as the back, is a common occurrence. However, melanomas occur with increased incidence on the legs in women and on the trunk in men. These data suggest that exposure to sunlight has a role in the etiology of melanoma, but they do not account for the occurrence of melanoma in areas of the body that have minimal exposure to sunlight.

Location of exposure is also important, with several studies in Australia, New Zealand, and the United States showing an increased incidence of melanoma near the equator.

Sunburn is a marker of excessive episodic exposure to UV radiation and, if occurring in childhood and adolescence, appears to do the most damage, leading to a subsequent development of melanoma. Therefore, efforts to educate the public about the hazards of UV radiation and the importance of sun-safe behaviors should begin in childhood. The American Cancer Society recommends prime time sun avoidance, sun-protective clothing, frequent reapplication of broad-spectrum sunblock with >30 SPF, and avoidance of tanning beds. The incidence of melanoma is influenced by skin pigment, with the lowest rates (0.8 per 100,000 population) occurring among blacks. On the contrary, incidence rates among the Celtic population in Australia and New Zealand are the highest in the world (40 per 100,000). The so-called melanoma phenotype consists of fair-complexioned individuals with blue eyes and red or blonde hair who freckle and burn easily upon brief sun exposure.

The location of melanomas is variable, with approximately one-fourth of all cutaneous melanomas occurring in the head and neck area. Of these, the majority occurs outside the hair-bearing scalp. However, the site distribution of malignant melanoma in blacks is strikingly different from that in whites, with approximately 70% of melanomas found on the palmar surface of the hands and plantar surface of the feet of blacks, compared with <5% in whites. Approximately 50% to 60% of melanomas arise from or near benign nevi. Benign nevi are extremely common and very few become malignant, and the triggering event for malignant transformation of benign nevi remains unknown. The one exception is congenital giant hairy nevus (bathing trunk nevus), which undergoes malignant transformation to melanoma in 10% to 30% of untreated lesions.

Familial malignant melanomas account for approximately 10% of all melanomas, but almost half of patients who have multiple primary melanomas have a family history of melanoma. Familial melanomas tend to occur at a younger age than sporadic tumors. In addition, any patient who has experienced a melanoma is at risk for a second melanoma.

A third recognized risk factor for hereditary melanoma is familial atypical mole and melanoma syndrome (FAM-M), previously called dysplastic nevus syndrome. Patients with familial melanoma have large premalignant nevi, predominantly over the shoulders, upper chest, and back. Hereditary melanoma and FAM-M are associated with genetic alterations in chromosomes 1p, 6q, 7, and 9; the genetic predisposition to malignant melanoma is also associated with the hereditary syndrome xeroderma pigmentosum, which is an autosomal recessive disorder characterized by defective DNA repair mechanisms required to repair damage caused by UV radiation.

Clinical and Histopathologic Characteristics

Melanoma is classified into four main morphologic subtypes: superficial spreading melanoma, nodular melanoma, lentigo maligna melanoma, and acral lentiginous melanoma. The T stage of tumor thickness, and ulceration, is predictive of outcome rather than the subtype. Melanoma has two distinct growth patterns: horizontal and vertical. The horizontal, or lateral, growth phase results in increasing lesion diameter but not an increased risk of distant spread. The vertical growth phase increases the likelihood of invasion, access to the lymphatics and/or blood vessels, and potential for metastatic spread.

Superficial spreading melanoma is the most common subtype of melanoma, accounting for approximately 70% of all cutaneous melanomas. It is most commonly found on the legs in women and on the back in men.

The peak incidence of superficial spreading melanoma occurs in the fifth decade. This tumor has both radial and vertical growth phases. Early superficial spreading melanoma lesions are of many colors (usually tan, brown, blue, and black). More advanced lesions have palpable nodularity, indicating the development of a vertical growth phase. Some of these tumors have depigmented areas representing spontaneous regression (Figure 22-8).



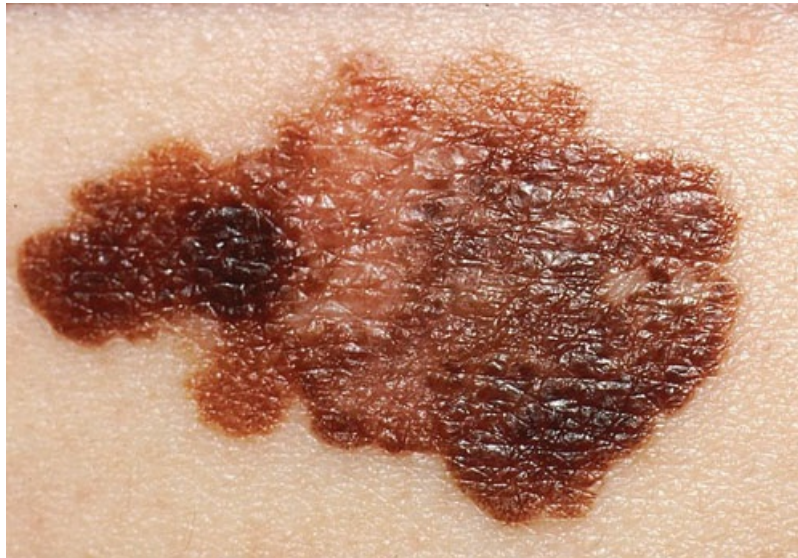

Figure 22-8 Superficial spreading melanoma demonstrating areas of regression.

Nodular melanoma accounts for approximately 10% to 15% of all cutaneous melanomas and is the most malignant subtype because of a dominant vertical growth phase. Nodular melanoma occurs twice as often in men as in women (Figure 22-9). The host cellular response is usually less than that seen with other types of melanoma. Nodular melanoma is blue-black in color with less variability in color and margins than superficial spreading melanoma.



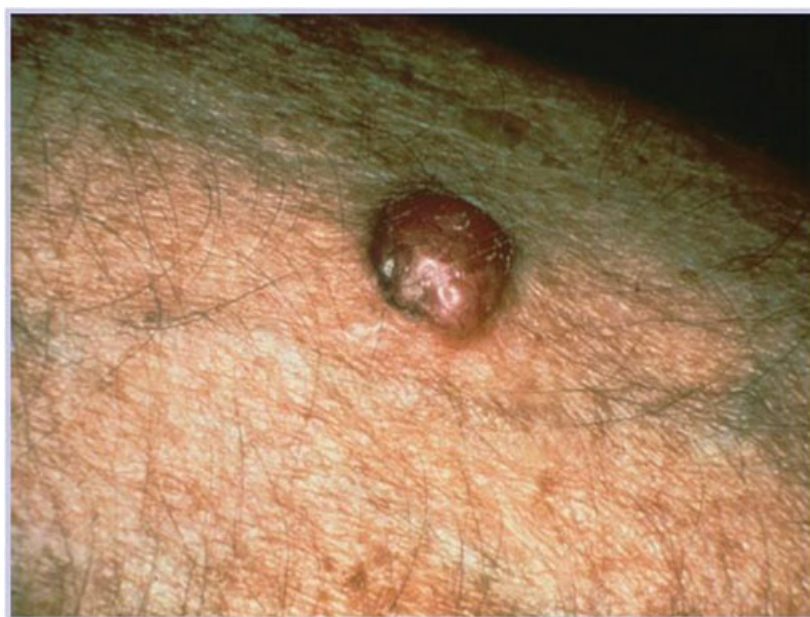

Figure 22-9 Nodular melanoma.

Lentigo maligna melanoma (Hutchinson's freckle) is the least aggressive subtype of melanoma and is characterized by slow, insidious growth. It tends to occur on the sun-exposed areas of the face, head, and neck of older people. This type of melanoma constitutes 5% to 10% of cutaneous melanomas. It usually begins as a circumscribed macular patch of mottled pigmentation, showing shades of dark brown, tan, or black (Figure 22-10). It is often referred to as "a stain on the skin." The median age at diagnosis is approximately 70 years, and women are affected more often than men. Although lentigo maligna melanoma has a slow, benign-appearing growth pattern, the margins are ill-defined, and therefore achieving a tumor-free margin can be challenging.



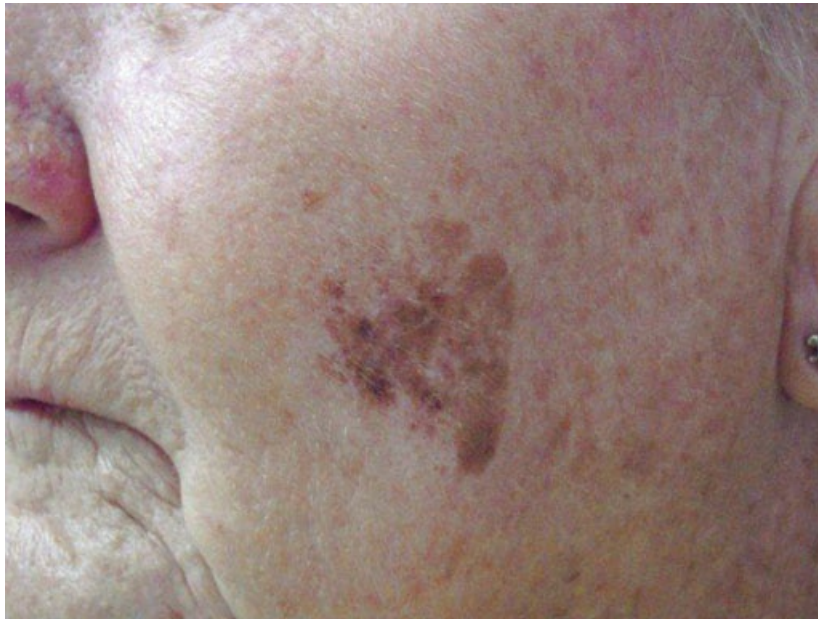

Figure 22-10 Lentigo maligna melanoma.

Acral lentiginous melanoma occurs on the palmar surface of the hands and the plantar surface of the feet (Figure 22-11) and in subungual (i.e., beneath the nail plate) sites (Figure 22-12). Acral lentiginous melanoma has both radial and vertical growth phases. Clinically, in the subungual location, the radial growth phase may be a streak in the nail associated with irregular tan-brown staining of the nail bed. Subungual melanomas frequently distort the nail plate and are often misdiagnosed as a fungal infection, resulting in a delay in diagnosis.



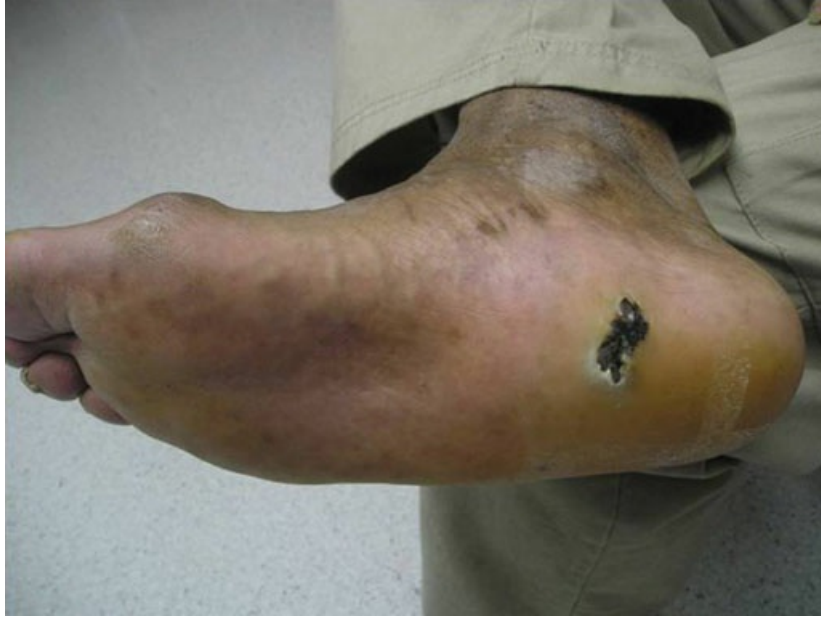

Figure 22-11 Acral lentiginous melanoma of the plantar surface of the foot.



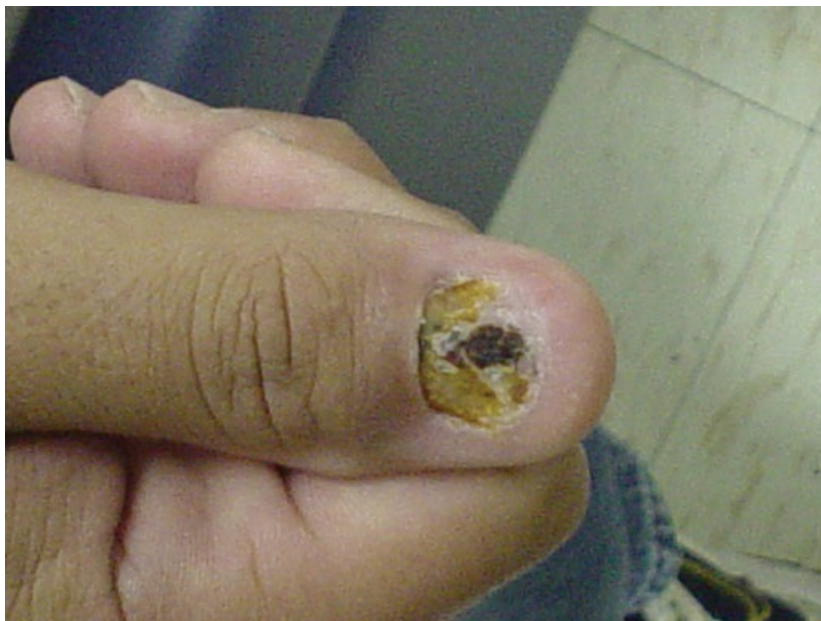

Figure 22-12 Subungual melanoma of the right thumb that has eroded the overlying nail plate.

Diagnosis

Because the skin is accessible to direct visual inspection, cutaneous melanoma is amenable to early detection and diagnosis. Patients with early stage “thin” melanomas (thickness < 1.0 mm) have a 5-year survival rate of 90%. A complete skin exam in a well-lit room is an essential part of any physical examination. A magnifying glass can be of value, and the clinician must inspect the scalp, palms, soles, and mucosa. A convenient mnemonic for the recognition of melanoma is the ABCDE rule:

A = Asymmetry: One-half of the skin lesion does not match the other half.

B = Border: The edges are ragged, irregular, or blurred.

C = Color: There is variation in the color with differing shades of brown, black, or blue.

D = Diameter: The lesion is larger than 6 mm (the size of a pencil eraser).

E = Evolution: The lesion has grown or changed since the last evaluation.

Any lesions exhibiting the above-mentioned criteria should be biopsied. Lesions that are occasionally confused with cutaneous melanoma include junctional nevi, compound nevi, intradermal nevi, blue nevi, BCCs, seborrheic keratoses, dermatofibromas, and subungual hemorrhage.

Full-thickness excisional biopsy down to subcutaneous tissue with a 1-to 3-mm margin of normal-appearing skin is the preferred method of biopsy. Excisional biopsy permits histopathologic analysis of the entire lesion to determine the depth of penetration. Accurate staging is critical for the management of melanoma. On the extremities, the incision is placed parallel to the long axis to facilitate primary closure. If the size or location of the primary site prevents excisional biopsy, then an incisional or punch biopsy is performed.

However, the possibility of sampling error must be considered when incisional or punch biopsy is performed. Shave biopsy is *not* the preferred method of biopsy because it fails to provide an accurate depth of invasion. In addition, shave biopsy can result in inflammatory cells at the base of the lesion that make a precise determination of the depth of invasion difficult when definitive excision follows a shave biopsy.

Staging

The characteristics of melanoma that are important in determining subsequent management and prognosis are tumor thickness, ulceration, nodal metastases, and distant metastases. Two systems are used to determine the depth of invasion, which predicts the risk of metastasis and determines the margin width required for re-excision. The Breslow system utilizes thickness of the tumor in millimeters from the granular layer of the epidermis to the deepest point of vertical growth. The Breslow system allows objective evaluation and easier comparison among pathologists. The Clark system for staging primary melanoma is based on the histologic level of invasion of the tumor. Level 1, or melanoma *in situ*, involves melanoma confined to the epidermis, level 2 involves invasion into papillary dermis, level 3 involves invasion to the junction of the papillary and reticular dermis, level 4 involves invasion into the reticular dermis, and level 5 involves deep invasion into the subcutaneous fat. A disadvantage of the Clark system is that pathologists may differ in their interpretation of the level of invasion. In addition, the Clark level is used only for staging when the Breslow tumor thickness is <1.0 mm.

The AJCC TNM system uses information from the Breslow system, considers whether the lesion is ulcerated, and adds information about the status of lymph nodes and distant metastases to provide a comprehensive staging system. (See also <https://www.cancer.org/cancer/melanoma-skin-cancer/detection-diagnosis-staging/melanoma-skin-cancer-stages.html>.)

Malignant melanoma can spread through both lymphatic and hematogenous routes. Lymphatic spread

can present clinically as in-transit metastases or as enlarged regional nodes. In-transit metastases occur when melanoma cells are trapped between the primary tumor and regional lymph nodes and produce a region of subcutaneous metastases more than 3 cm from the primary site. Distant metastasis from melanoma occurs most commonly in skin, subcutaneous tissue, and distant lymph nodes. Lung, brain, liver, and bone are less frequent sites and convey a worse prognosis.

Treatment

Definitive surgical treatment of primary melanoma involves a wide excision of the surrounding normal skin and subcutaneous tissue. The goal of wide local excision is to remove all melanoma cells while minimizing morbidity, cosmetic disfigurement, functional impairment, and cost. The recommended width of excision of a melanoma has declined over the last 20 to 30 years, and there are now evidence-based guidelines for margins of excision dependent on the tumor thickness. A margin of 1.0 cm is generally recommended for thin melanomas ≤ 1.0 mm in depth. For melanomas >1 mm thick, 2-cm margins of excision are recommended. Most wide excisions can be closed primarily and skin grafts avoided.

If regional lymph nodes are palpable on physical examination, regional node dissection is performed. In the absence of lymphadenopathy, SLN biopsy can accurately stage patients by determining the histologic status of the draining nodes. Per NCCN guidelines, SLN biopsy should be discussed with patients whose melanomas are <0.8 mm combined with adverse features, or ≥ 0.8 mm. Adverse features include high mitotic age in a young patient or lymphovascular invasion. SLNs are the principal nodes that drain the skin where the melanoma is located and provide prognostic information about the remainder of the lymph node basin. The technique of SLN biopsy involves the use of a dye and/or a radiolabeled material injected intradermally around the primary site of the melanoma. An incision is made over the draining regional lymph basin, and all clinically suspicious, radioactive, and/or blue lymph nodes are removed. If the sentinel nodes are negative, there is a $>95\%$ chance that the remaining lymph nodes are tumor free. If the sentinel node is positive, then a complete node dissection is recommended for staging and local control. The sensitivity and predictive value of SLN biopsy can be improved using immunohistochemistry methods that identify proteins unique to melanoma cells and using reverse transcriptase polymerase chain reaction to identify genes unique to melanoma cells. Although these methods increase the sensitivity of melanoma detection, the routine use of reverse transcriptase polymerase chain reaction in staging melanoma is still under evaluation to determine its utility and predictive value.

Adjuvant treatment is given in addition to primary surgical therapy when all detectable disease has been removed, but where there remains a high risk of relapse because of occult disease. Patients with melanoma should be managed in a multidisciplinary setting and patients with advanced disease should be offered clinical trial enrollment. For stages IIB and IIC, IFN- α , a proinflammatory cytokine, can be given. For stage III melanoma, with involved regional lymph nodes, options also include immunotherapy such as nivolumab, ipilimumab, and agents that target mutated *BRAF* genes. Local recurrences and in-transit metastases can be treated with intralesional injection or isolated limb perfusion with chemotherapeutic agents.

Most distant metastases develop within 5 years of diagnosis, but delayed recurrences of melanoma may occur even decades after diagnosis. Surgery is the main treatment for metastatic melanoma. Although resection of isolated distant metastasis may improve survival and quality of life, it is rarely curative. Metastatic

disease to the brain can be treated with stereotactic radiosurgery or resection followed by adjuvant radiotherapy (RT). Pulmonary and liver metastases may be resected depending upon the disease-free interval, location, and the number of metastases. Hepatic metastases may be ablated by nonresectional methods such as radiofrequency ablation. Cytotoxic chemotherapy regimens and adjuvant RT can also be considered for metastatic and unresectable disease.

Like other skin cancers, melanoma requires close follow-up with yearly skin exams for life. Full-body skin examinations should occur every 6 to 12 months for the first 5 years, and annually thereafter. During these examinations, any signs or symptoms of metastatic disease should be investigated using radiographic imaging.

MALIGNANT DISEASES OF THE SOFT TISSUE

Sarcoma

Adult soft tissue sarcomas (STS) are rare tumors derived from embryonic mesoderm that represent approximately 1% of adult malignancies. STS can develop from fat, muscle, nerves, blood vessels, and other connective tissues. The evaluation and treatment of patients with STS require a multidisciplinary team with demonstrated expertise in the management of these tumors.

There are over 100 subtypes of STS in the most recent WHO classification, the most common being undifferentiated high-grade pleomorphic sarcoma, gastrointestinal stromal tumor (GIST), liposarcoma, leiomyosarcoma, synovial sarcoma, and malignant peripheral nerve sheath tumors. Although ectodermal in origin, peripheral nerve sheath tumors are included in this group because of similarities in behavior and management with STS. The location of the primary tumor strongly influences treatment and outcome. The approximate anatomic distribution is as follows: leg, 40%; trunk, 15.5%; pelvis, 15%; arm, 14%; abdomen, 8%; and head and neck, 7%. Tumor stage is strongly influenced by the grade of the tumor, taking into consideration cellular differentiation, mitotic count, and tumor necrosis. STS rarely metastasize to regional lymph nodes, more commonly spreading to the lungs or to the peritoneum and liver in the case of abdominal tumors.

Incidence and Etiology

There are approximately 13,000 new cases and 5,000 deaths from sarcoma annually in the United States. It is thought that sarcomas arrive *de novo* and not from a preexisting benign lesion. For the majority of patients, the etiology is unknown. Patients with sarcoma may present with a history of trauma that calls attention to the area; however, a causal relationship has never been established. Risk factors that have been associated with sarcoma occurrence include occupational exposures, radiation, chronic lymphedema, viral infections, and both germline and somatic mutations in oncogenes and tumor suppressor genes.

A variety of chemical agents and carcinogens have been linked to the development of sarcoma. Asbestos (hydrated silicate) is associated with the development of pleural mesothelioma. Exposure to phenoxyacetic acid herbicides (lawn pesticides) and their by-products has been associated with increased incidence of sarcomas. Exposure to arsenic and polyvinyl chloride has been associated with the development of the particularly aggressive hepatic angiosarcoma.

There is an 8-to 50-fold increase in incidence of sarcoma reported in patients treated with high-dose

radiation for carcinoma of the breast, cervix, ovary, testes, and lymphatic system. To be diagnosed as a radiation-associated sarcoma, the lesion must be in the radiated field, be of a different histology than the primary irradiated tumor, and develop after a latency period of at least 3 years. The most common type of STS seen in irradiated fields is undifferentiated pleomorphic sarcoma, previously known as malignant fibrous histiocytoma. Postirradiation cutaneous angiosarcoma can arise in irradiated tissues at a shorter time interval than other STS. Angiosarcoma can also arise in the context of arm lymphedema after axillary dissection for a carcinoma of the breast, which is known as Stewart-Treves syndrome.

Germline mutations in the tumor suppressor gene p53 cause the Li-Fraumeni syndrome and increase the risk of rhabdomyosarcoma, osteosarcoma, and other STSs, as well as brain tumors, early-onset breast carcinoma, leukemia, and adrenocortical carcinoma. Germline mutations in the neurofibromatosis type 1 gene *NF1* produce Von Recklinghausen syndrome with an associated 10% lifetime risk of malignant peripheral nerve sheath tumors (MPNST, or neurofibrosarcoma). Gardner's syndrome (a subset of familial polyposis patients) is associated with an increased incidence of desmoid tumors (aggressive fibromatosis). The familial polyposis syndromes are caused by a mutation in the adenomatous polyposis coli (*APC*) gene. Patients with familial or bilateral types of inherited retinoblastoma carry a mutant copy of the *RB* gene and are predisposed to secondary bone and soft tissue tumors.

A high percentage of STS contain somatic genetic aberrations, including specific genetic mutations and nonspecific genetic alterations associated with complex, unbalanced karyotypes. Molecular genetic testing has emerged as a powerful ancillary testing approach to identify STS types and render prognostic information. The number of genomic alterations correlates with the histologic grade and aggressiveness of sarcomas. An ever-increasing number of somatic gene mutations have been found in STS, including those of the *NF1*, *P13KCA*, *TP53*, *ATRX*, *RB*, *MDM2*, *CDK4*, *YEATS4*, and *HMG2* genes. Unique nonrandom chromosomal translocations have been found in many STS, including Ewing's sarcoma, clear-cell sarcoma, myxoid/round-cell liposarcoma, alveolar rhabdomyosarcoma, desmoplastic small round-cell tumors, synovial sarcoma, and dermatofibrosarcoma protuberans. Abnormal somatic genetic protein products provide potential targets for sarcoma-specific therapy.

Clinical Presentation

The most common presentation of an STS is a slowly enlarging painless mass. Although one-third of patients are completely asymptomatic, associated presenting symptoms may include pain, compressive symptoms, fever, and weight loss. Sarcoma tends not to invade other structures, but rather to have a pushing type of growth along tissue planes. In addition, these tumors tend not to compress luminal structures, such as the intestine or blood vessels. The presence of significant neurovascular or GI compressive or obstructive symptoms implies locally advanced disease. Additional worrisome clinical features are a history of a rapid growth and presence of lymphadenopathy. Although benign soft tissue masses are very common, a mass that is increasing in size, measures over 5 cm, or is painful should be considered an STS until proven otherwise.

Diagnosis and Staging

Patients with suspected STS should be referred to a specialist for diagnosis and definitive treatment. Ultrasound can be used as a screening exam to evaluate for any suspicious characteristics, such as heterogeneity, necrosis, or margin irregularity. Plain x-ray films are useful in the initial assessment of masses

associated with bones and joints, and in evaluating for bone destruction. When a patient presents with a clinically suspicious mass, appropriate imaging and staging studies are carried out to determine the extent of local disease and whether there is any metastatic disease (Figure 22-13).

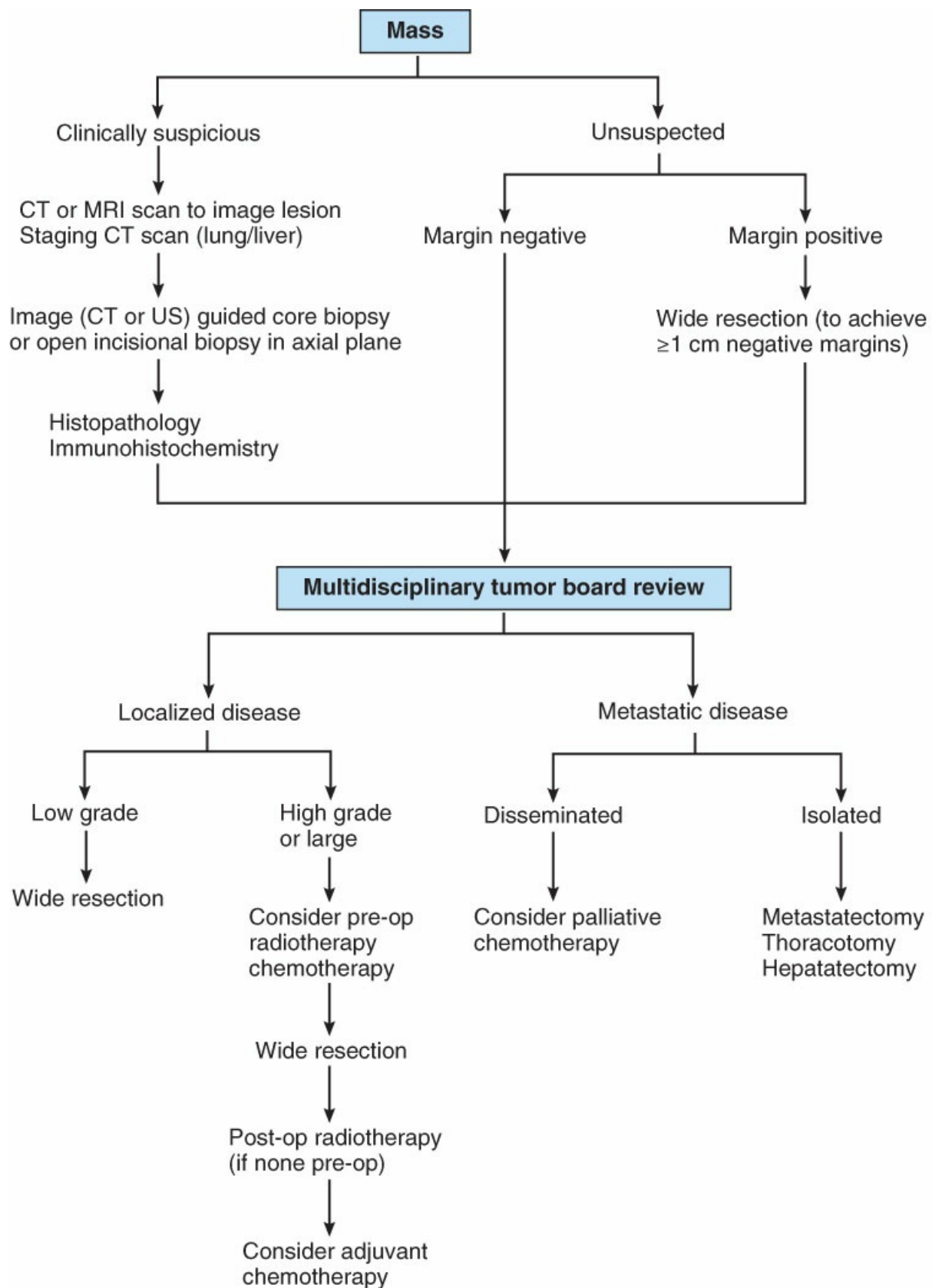

Figure 22-13 Management algorithm for adult soft tissue sarcoma. CT, computed tomography; MAID, mesna, doxorubicin, ifosfamide, and dacarbazine; MRI, magnetic resonance imaging; US, ultrasound.

MRI is valuable in assessing soft tissue masses of the extremities, thorax, head, and neck, whereas CT is utilized for the delineation of retroperitoneal and visceral sarcomas. PET and PET/CT are not recommended for initial evaluation of patients with suspicious soft tissue masses unless an MPNST is suspected in a patient with neurofibromatosis.

Core-needle biopsy of the suspicious mass is undertaken after discussion in a multidisciplinary setting to ensure the biopsy is done in the correct location in a region of viable tumor. FNA is not recommended as a primary diagnostic tool because of the lack of adequate tissue to assess tumor histology or grade. Endoscopic or image-guided biopsy may be necessary for thoracic, abdominal, pelvic, or deep-extremity tumors. Multiple cores are encouraged to rule out tumor heterogeneity and to ensure that detailed histologic and immunohistochemistry studies can be performed. If core biopsy yields inadequate tissue for diagnosis, then an open biopsy is performed in the axial plane that would be used for excision of the lesion, with minimal dissection and careful attention to hemostasis, per NCCN guidelines. Resection with adequate margins of normal tissue will be sufficient for the management of small (≤ 5 cm), superficial, well-differentiated lesions. All other tumors require multidisciplinary management, with many of the components of treatment decided by a team prior to definitive surgery.

STSs arise from a variety of cell types, and are, therefore, challenging to diagnose. Anatomic location and histology are used to narrow down the list of potential tumor types. Using panels of immunohistochemical stains, a pathologist can accurately identify the more common histologic types. For example, myogenin identifies the immature skeletal muscle of rhabdomyosarcoma, whereas CD31 identifies the vascular endothelium of angiosarcoma. Molecular assays can also be used to identify genetic abnormalities unique to specific STSs. Once identified, histologic subtypes allow STS to be classified as having either limited or significant metastatic potential. Lymph node metastases are not a common feature of sarcoma, occurring in $<5\%$ of tumors, exceptions being histologic subtypes such as epithelioid sarcoma, rhabdomyosarcoma, clear-cell sarcoma, and angiosarcoma. The metastatic tumor spread is hematogenous, primarily to the lung; however, in advanced disease, subcutaneous metastases are not uncommon. For intra- and retroperitoneal disease, liver metastases and eventual sarcomatosis (extensive sarcoma tumor nodules within the peritoneal cavity) are common in the terminal phases of the disease.

As with other cancers, sarcoma is staged according to the AJCC staging criteria. The overall clinical behavior of most sarcomas is similar and is determined by anatomic location, grade, and the size of tumor. Smaller lesions (≤ 5 cm T1 lesions) tend to have a better prognosis. Tumor grade (Table 22-4) also provides important prognostic information, with higher-grade lesions more likely to spread or recur. Prior to any definitive surgical procedures, a metastatic workup is performed. Chest CT is recommended for the assessment of pulmonary metastatic disease. CT of the abdomen and pelvis are also recommended in patients with round-cell or myxoid liposarcomas because of their propensity to metastasize to the abdomen and retroperitoneum.

TABLE 22-4 Definition of FNCLCC Histologic Grade

Grade	Grade = Sum of Differentiation, Mitotic, and Necrosis Scores
GX	Grade cannot be assessed
G1	Total count = 2 or 3
G2	Total count = 4 or 5
G3	Total count = 6, 7, or 8
Differentiation Score	Definition
1	STS closely resembling normal adult tissue (<i>low-grade leiomyosarcoma</i>)
2	STS for which histologic typing is certain (<i>myxoid/round-cell liposarcoma</i>)
3	Embryonal and undifferentiated STS, doubtful type, synovial, osteosarcoma, Ewing, PNET of soft tissue
Mitotic Count Score	Definition
1	0–9 Mitoses per 10 HPF
2	10–19 Mitoses per HPF
3	≥20 Mitoses per HPF
Necrosis Score	Definition
0	No necrosis
1	<50% Necrosis
2	≥50% Necrosis

FNCLCC, *Fédération Nationale des Centres de Lutte Contre le Cancer*; HPF, *high-power field*; PNET, *primitive neuroectodermal tumor*; STS, *soft tissue sarcoma*.

From Amin Mb, Edge SB, Greene FL, et al, eds. AJCC Cancer Staging Manual. 8th ed. New York, NY: Springer International Publishing; 2017.

Treatment

STSs are predominantly treated with surgery. The surgical goals include local control while maximizing function and limiting morbidity. Therapy is individualized; however, the surgeon strives for total en bloc removal without traversing the tumor, obtaining adequate margins (at least 1 cm) of normal tissue completely surrounding the tumor. Surgical therapy alone may be all that is required for the successful management of small (<5 cm), low-grade, superficial (to fascia) tumors. Larger and/or high-grade STS warrant adjuvant (in addition to, but after, surgery) radiation therapy. In addition, when the ability to obtain a 1-cm margin is in doubt owing to the close proximity of vital structures such as major nerves or arteries, adjuvant or neoadjuvant (in addition to, but before, surgery) radiotherapy, or chemoradiotherapy is employed. This strategy improves not only the limb-sparing rate (fewer amputations) but also local control. Administering neoadjuvant radiotherapy for retroperitoneal tumors can be problematic, given the limited tissue tolerances of certain organs (e.g., liver, 2,000 rads). When margins are positive or very close (<2 mm), the local recurrence rate approaches 100%. Although systemic adjuvant chemotherapy is commonly utilized in children with STS, its use in adults is on an individualized basis, carefully balancing the potential benefit with anticipated toxicities.

Superficial

Figure 22-14A shows an example of a young woman with type 1 neurofibromatosis in whom a single neurofibroma degenerated into an MPNST (neurofibrosarcoma). Figure 22-14B shows neovascularization of the skin overlying the tumor as well as café-au-lait spots visible on the anterior abdominal wall. Wide local resection was performed, including 2-cm margins of skin and subcutaneous tissue plus the deep fascia. A rotation flap and skin graft were required to close the resultant defect. The lesion was low grade and did not require any adjuvant chemotherapy or radiotherapy.

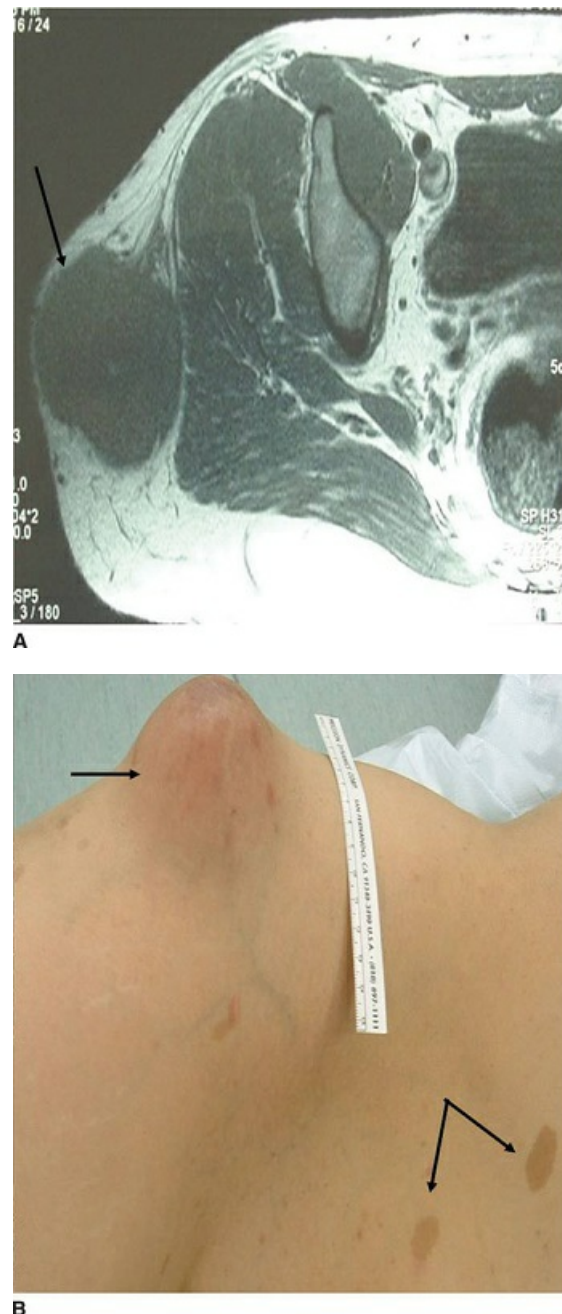

Figure 22-14 Malignant peripheral nerve sheath tumor (neurofibrosarcoma) in a patient with type 1 neurofibromatosis (G1T2N0M0). **A**, Magnetic resonance imaging of a primitive neuroectodermal tumor (PNET) tumor of right hip; *arrow* indicates tumor. **B**, PNET tumor, clinical view. *Upper arrow* shows area of neovascularization over the tumor; *lower arrows* show café-au-lait spots typical of Von Recklinghausen

syndrome.

Deep

Figure 22-15 shows a sarcoma in a 56-year-old man who presented with a 3-month history of a rapidly expanding mass involving the adductor compartment of the thigh. The skin overlying the lesion was warm to the touch. Neoadjuvant external-beam radiotherapy (6,500 rads over 6 weeks) was administered to arrest the rapid growth and to assist in achieving negative surgical margins. Surgery was performed 6 weeks following completion of radiotherapy. A wide resection of the tumor was not possible because of close proximity to the neurovascular bundles. Therefore, a “marginal” resection (close or narrow margins) was performed to save the patient’s limb. As a result of the high-grade and aggressive nature of this lesion, the patient received six cycles of adriamycin-based combination chemotherapy postoperatively.

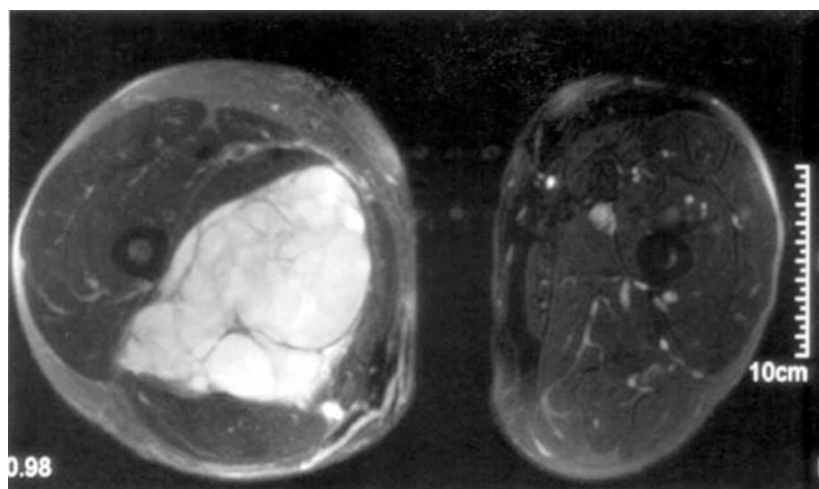

Figure 22-15 Sarcoma of the thigh (G3T2N0M0).

Retroperitoneal Sarcoma

Figure 22-16 demonstrates a large heterogeneous right retroperitoneal liposarcoma, which has pushed the right kidney out from the retroperitoneal space. Two components of the tumor are visible: the darker, lateral area more consistent with simple fat and a more solid central component compressing the aorta. Retroperitoneal STSs are typically asymptomatic until they reach a large size and compress or invade surrounding structures. The differential diagnosis includes lymphoma and metastatic germ cell tumors. A thoracoabdominal incision was necessary to completely excise this tumor. En bloc resection required resecting the tumor, right kidney, adrenal gland, and right colon. Complete surgical excision with negative (R0) margins is, in most cases, the only curative treatment. Unfortunately, the ability to achieve a wide resection margin within the peritoneum or retroperitoneum is almost impossible owing to adjacent vital structures, and local recurrences are common. Neoadjuvant radiation therapy may be recommended for large, high-grade, or initially unresectable tumors. Intraoperative radiation therapy can also be considered if a close margin is anticipated. Adjuvant RT is considered, although not routinely, for intermediate/high-grade histology or positive resection margins, within the tolerance of surrounding structures. Adjuvant chemotherapy is generally not administered outside of a clinical trial.



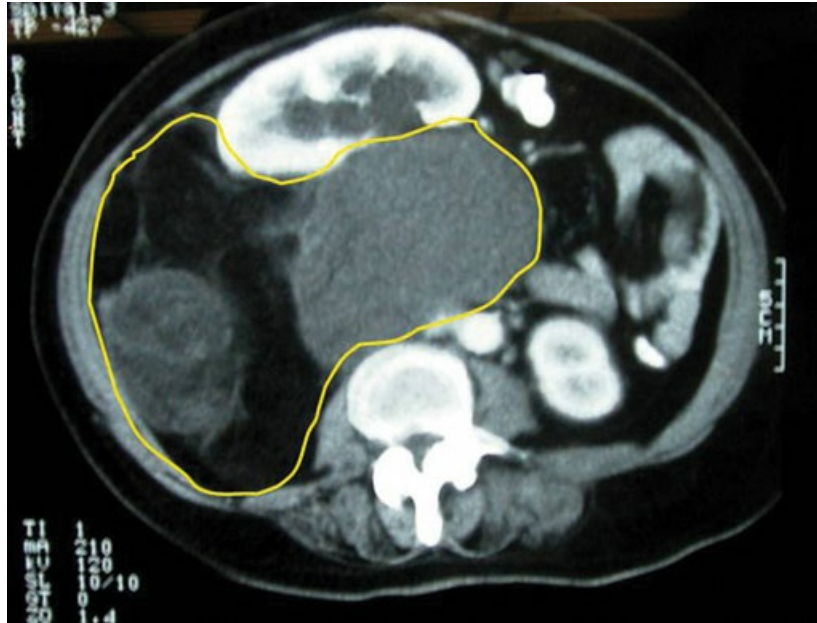

Figure 22-16 Retroperitoneal liposarcoma. *Line* indicates the extent of tumor, with denser liposarcoma being the more dedifferentiated parts. Note how the right kidney has been pushed from its normal location to lie just under the anterior abdominal wall.

Figure 22-17A shows a CT scan of a large pelvic sarcoma. The rectum, prostate, urethra, and bladder are intimately related to this 12-cm tumor, and, as a consequence, an anterior and posterior total pelvic exenteration (removal of the tumor, rectum, and bladder with permanent colostomy and ileal conduit) was necessary to completely resect this tumor. Figure 22-17B is the postresection CT scan, showing loops of small bowel filling the space left by the pelvic organs and tumor.



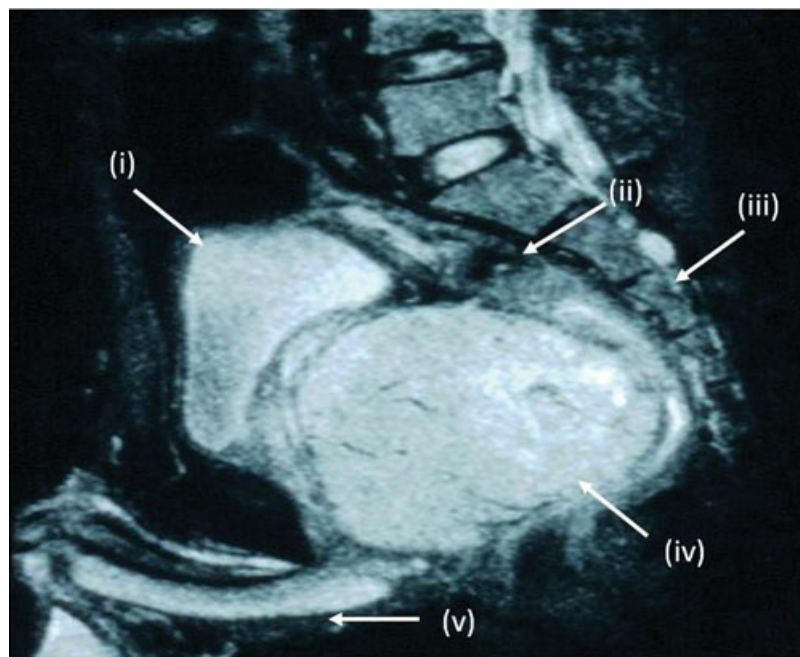

A

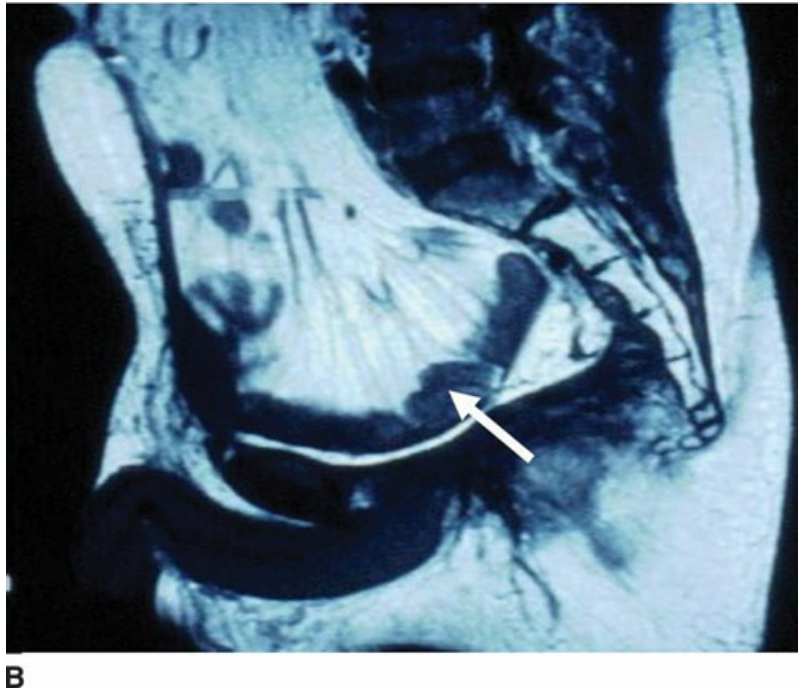

Figure 22-17 Pelvic sarcoma. A, Preoperative magnetic resonance imaging (MRI): (i) bladder; (ii) rectum; (iii) sacrum; (iv) tumor; (v) corpus cavernosum. B, Postoperative MRI following pelvic exenteration. Note how a loop of small bowel (*arrow*) and its mesentery have now filled the pelvis where the tumor, bladder, and rectum used to be.

Management of Local Recurrence

Even in the presence of local recurrence, STS remains primarily a surgical disease. Typically, sarcomas recur within 2 years of the original presentation. Confirmation of the diagnosis of local recurrence is done by image-guided core biopsy. Imaging studies (CT and/or MRI) are required to delineate the extent of local recurrence and determine further resectability. Additional imaging studies are carried out (chest CT) to restage the patient for metastatic disease. Excision of local recurrence is always attempted; however, obtaining clear margins may not be feasible. In extremity STS, extensive involvement of vital structures may warrant amputation. If the recurrence is isolated and can be managed with resection and there is no associated metastatic disease, long-term prognosis may not be impacted. However, the outcome of patients who develop local recurrence is poorer than that of those who do not, and further local recurrence and subsequent development of metastatic disease is heavily dependent on the adequacy of the original surgery, grade of the original tumor, and subsequent recurrences. Dedifferentiation from low to high grade is uncommon but may occur in liposarcoma. If not previously administered, radiotherapy may be of value in controlling further local recurrence or making unresectable local recurrence resectable. Alternate delivery of RT, such as brachytherapy or intensity-modulated RT, can be considered in the previously radiated patient.

Management of Distant Disease

The majority of patients who develop distant metastatic STS are incurable; however, opportunities for cure should not be overlooked. Per NCCN guidelines, isolated metastases can be treated with metastasectomy with or without preoperative or postoperative chemotherapy and with or without RT. Other management options

are ablation, embolization, or stereotactic body radiation therapy. Resection of isolated pulmonary metastases can result in survival rates of up to 40%. Additional palliative options in the face of more widely disseminated disease include observation and supportive care. Palliative chemotherapy, usually doxorubicin-based combination chemotherapy, is administered to improve quality of life and prolong survival. Response rates to chemotherapy are poor and the median survival after developing distant metastases is 12 to 19 months. However, survival is dependent upon tumor biology and despite unresectable disease, some patients survive 2 to 3 years. Enrollment in clinical trials testing new strategies should be encouraged. Novel therapies are being developed, including next-generation sequencing, to identify candidates for molecularly targeted therapies.

Prognosis

Overall, patient 5-year survival rate ranges from 90% for superficial low-grade tumors to 20% for advanced (metastatic, or large, deep, or high-grade local) disease. In addition, resection margin involvement is an unfavorable survival factor (Table 22-5). Blood tests are not of value in the follow-up of STS. For patients with superficial low-grade stage I STS excised for cure, clinical examination every 6 months (for the first 2 to 3 years), then yearly, is adequate follow-up. Chest imaging using x-ray or CT every 6 to 12 months can be considered. For deep-extremity or retroperitoneal stage II/III STS, imaging with CT or MRI will detect local recurrence. A baseline postoperative imaging study is helpful for later comparison. Because these tumors have a higher risk of metastasizing, chest x-ray or chest CT is recommended, beginning every 3 to 6 months for 2 to 3 years, then every 6 months for 2 years, then annually.

TABLE 22-5 Prognostic Factors for Soft Tissue Sarcomas

Factor	Prognosis	
	Favorable	Unfavorable
Grade	Low	High
Size	<5 cm	>5 cm
Primary site	Superficial	Deep
Surgical margin	Clear	Involved

Specific Sarcomas and Sarcoma-Like Lesions

Gastrointestinal Stromal Tumor

GIST represents a subgroup of sarcoma arising from the cell of Cajal in the myenteric plexus in the muscularis mucosa of GI neural origin (Figure 22-18). Tumors most commonly occur in the stomach and proximal small intestine; however, they also develop in the more distal GI tract, omentum, mesentery, and peritoneum. They may be asymptomatic or present with GI bleeding or abdominal pain. GISTs occur primarily in middle-age and older individuals, and approximately 5% are part of inherited familial syndromes. CT with IV/oral contrast is utilized to characterize the tumor, which has a smooth border and enhances brightly with IV contrast. These tumors are unique in that they have a specific genetic makeup and may express CD34 (hematopoietic progenitor cell antigen) and CD117 (C-kit protein, a membrane receptor with

a tyrosine kinase component) antigens. GIST is characterized by the presence of somatic mutation of c-kit (80% to 85%) or platelet-derived growth factor receptor-A (PDGFR-A) gene (10%), whereas 5% to 10% harbor none of these gene mutations. Unlike other STSs, GIST uncommonly metastasizes to the lungs but almost always recurs in the liver and/or peritoneal surface. Tumor size, mitotic rate, and location correlate with the rate of progression-free survival. Histologic tumor grade is determined by mitotic rate. Surgical resection should strive for negative margins, and regional lymphadenectomy is usually not indicated. In the past, this tumor had a poor prognosis; however, the recent development of targeted chemotherapy in the form of tyrosine kinase inhibitors targeting c-kit and PDGFRA, such as imatinib mesylate, has shown impressive results in reversing and stabilizing metastatic disease. In the metastatic setting, 3 to 9 months of imatinib therapy followed by hepatic metastasectomy can provide prolonged progression-free survival. Postoperatively, long-term tyrosine kinase inhibitor therapy is generally recommended.

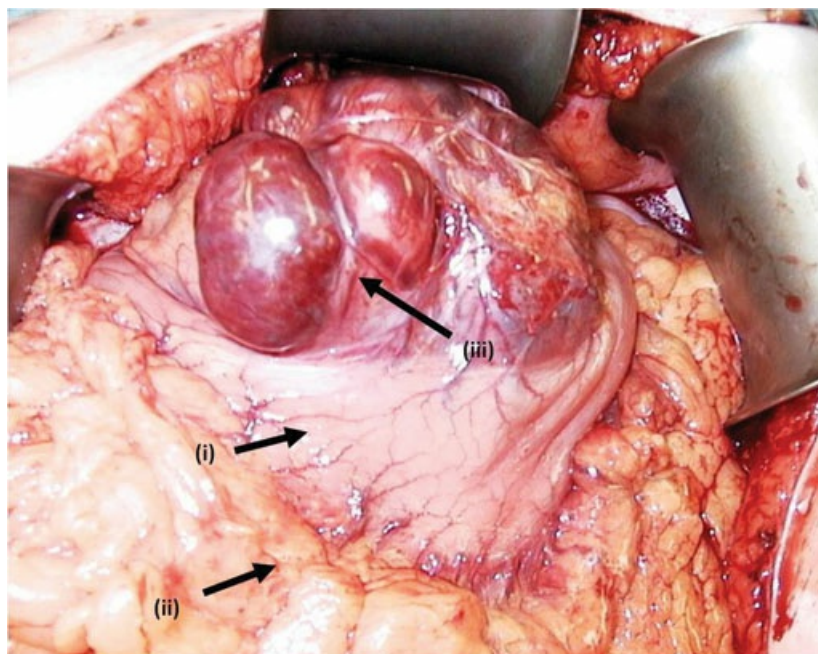

Figure 22-18 Gastrointestinal stromal tumor of the stomach: (i) stomach; (ii) greater omentum; (iii) tumor—note the “encephaloid” (looping-like brain substance) appearance.

Dermatofibrosarcoma Protuberans

Dermatofibrosarcoma protuberans (DFSP) is a rare, locally aggressive STS arising from the skin, with limited metastatic potential. A small percentage can contain a high-grade sarcomatous component. Tumors present as asymptomatic indurated plaques that slowly enlarge and are most commonly located on the trunk and proximal extremities. The clinical differential diagnosis is broad, and definitive diagnosis is made by core-needle or incisional biopsy. DFSP is usually characterized by the presence of chromosomal translocation between q17 and q22, resulting in the formation of fusion gene *COL1A1-PDGFB*. The fusion *PDGFB* is functional and will activate PDGFRB, leading to proliferation of the tumor. Definitive wide local excision with clear margins is essential to minimize local recurrence. Adjuvant radiation therapy may also be considered to decrease the local recurrence rate; however, it is not a substitute for adequate surgical resection. Systemic therapy with imatinib has shown benefit in patients with advanced DFSP. Although the majority of

recurrences present within 3 years, lifelong surveillance is recommended. Figure 22-19A shows the obvious nodularity of a subcutaneous lesion of the thigh. A wide resection was taken incorporating the vastus medialis muscle. The defect (Figure 22-19C) was covered with a meshed split-thickness skin graft (Figure 22-19D). Figure 22-19E shows the results 1 month postoperatively.

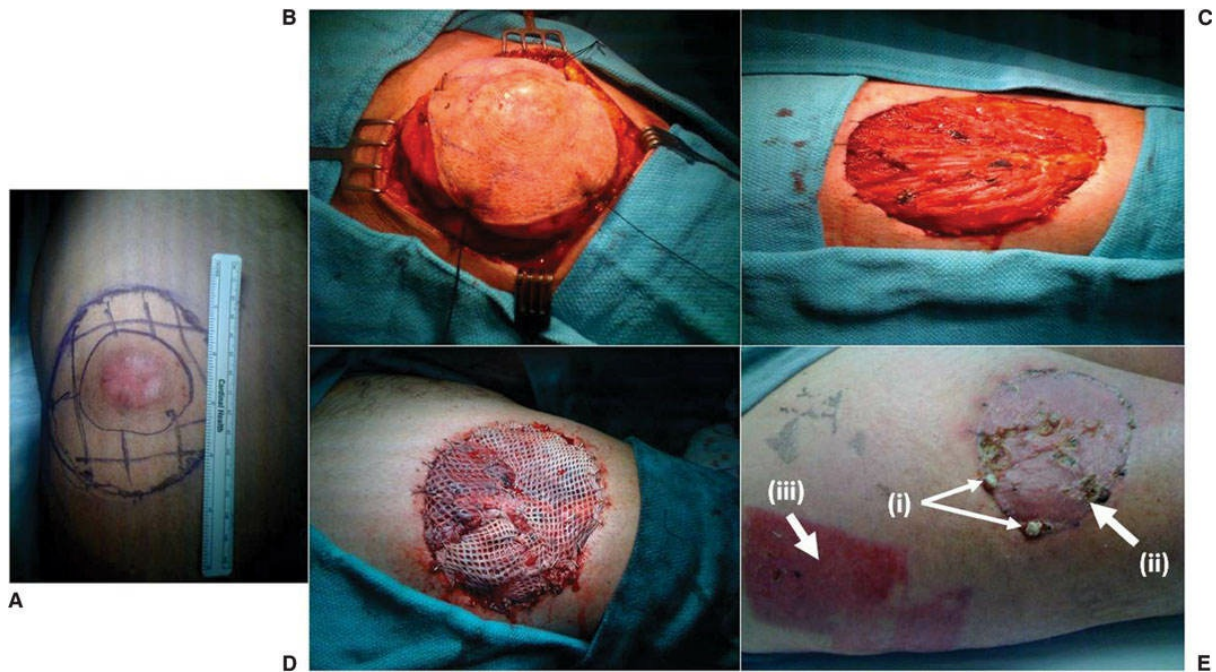

Figure 22-19 Dermatofibrosarcoma protuberans of right thigh. A, Tumor with 3-cm resection margin marked out. B, Wide resection of tumor, including deep fascia of the vastus medialis muscle, to achieve negative resection margins. C, Vastus medialis. D, Meshed skin graft applied to resection site. E, 1 month postop: (i) areas of overgranulation treated with silver nitrate; (ii) 100% “take” of skin graft; (iii) skin graft donor site.

Desmoid (Aggressive Fibromatosis)

Desmoid tumors are a rare locally aggressive malignancy of fibrous tissue with low metastatic potential. An example of the MRI appearance of this lesion is seen in Figure 22-20. Typically, these lesions have a propensity for local recurrence and infiltration within muscle and soft tissue, which can prove fatal. Between 5% and 15% are associated with familial adenomatous polyposis mutations of the *APC* gene. They have also been associated with high estrogen states, such as pregnancy. Primary observation is acceptable for asymptomatic tumors. Surgical treatment consists of a wide resection with negative microscopic margins, if feasible. When this is not possible, radiotherapy is a reasonable primary therapeutic option. More recently, evidence has emerged that some tumors may respond to nonsteroidal anti-inflammatory drugs, tamoxifen, or some combination of these agents. Response to these agents is typically slow but can continue for months or years. For recurrent lesions, a combination of surgery, radiation, and chemotherapy is used. Tyrosine kinase inhibitors, such as imatinib, are effective for unresectable, recurrent, and/or metastatic desmoid tumors. In cases of extensive local disease, imatinib can be used neoadjuvantly, which can render the tumor resectable after months of therapy. Cytotoxic chemotherapy can also be utilized for tumors that are advanced, are unresectable, or have failed prior therapy.



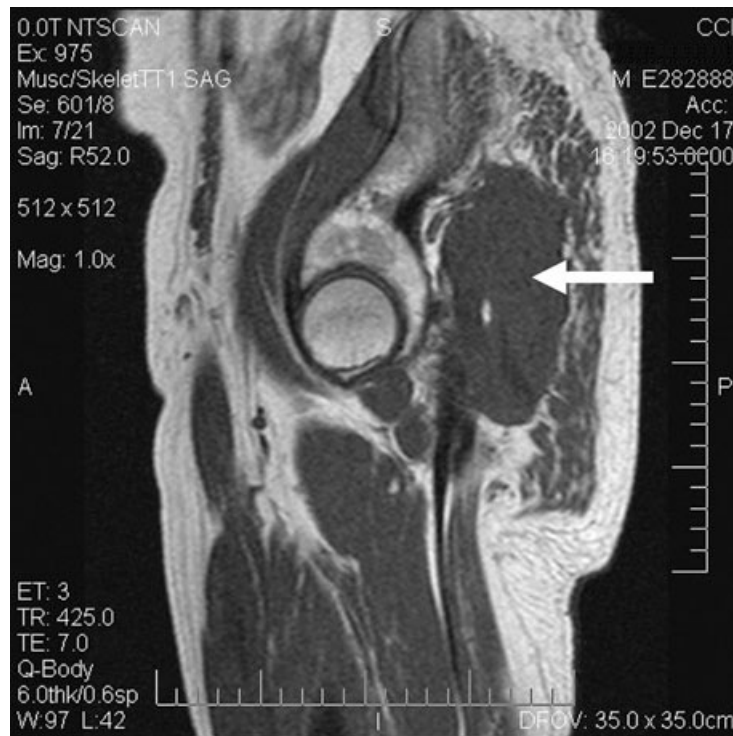

Figure 22-20 Aggressive fibromatosis of the buttock.

Kaposi's Sarcoma

Kaposi's sarcoma (KS) is a low-grade malignancy that in the past was largely limited to elderly Jewish men of Mediterranean descent and to people from sub-Saharan Africa. With the AIDS epidemic, the incidence of KS has increased. There are now four subtypes of KS based on epidemiologic variations: classic KS; African endemic KS; iatrogenic (immunosuppression-related) KS; and epidemic, AIDS-associated KS. KS is the most common neoplastic complication of AIDS and is considered an AIDS-defining illness. Homosexual and bisexual men are much more likely to have KS than others with AIDS. This finding suggests a sexually transmitted etiology in this patient population, and the causative agent appears to be human herpesvirus 8 (HHV8). Iatrogenic KS can occur in patients immunosuppressed by drug therapy and may regress if the immunotherapy is halted.

KS lesions initially appear as asymptomatic, flat, blue patches that resemble a hematoma. Later, they become raised, rubbery nodules. Non-AIDS KS is typically indolent, cutaneous, and found on the lower extremities. AIDS-related KS often begins in the perioral mucosa, most commonly, in the palate. AIDS-related KS is often multifocal, with rapid spread to the lymph nodes and associated lymphedema. It often involves the GI tract, presenting as GI bleeding, obstruction, and dysphagia. Other areas that can be involved include the respiratory organs, liver, spleen, and bone marrow. Biopsy demonstrates an angiosarcoma with fibroblasts, spindle cells, and increased capillary growth. Risk assessment of AIDS-related KS is based on tumor location, immune status including CD4 counts, and associated systemic illness/performance status.

Classic KS lesions that are localized and symptomatic can be managed by excision or curettage. In AIDS-related KS, potent combination antiretroviral therapy (ART) is effective and may be the only therapy required for symptom palliation. A small percentage of patients may develop progression of KS with the initiation of ART. Discontinuation of systemic steroids can also facilitate regression. Local treatment options for

symptomatic sites include intralesional chemotherapy, usually vinblastine, or radiation therapy for larger areas. Systemic chemotherapy is reserved for advanced symptomatic or rapidly progressive KS. Pegylated liposomal doxorubicin is the first-line agent, with response rates of 30% to 60%. The tolerability of liposomal doxorubicin can be poor in this population due to their poor performance status, concurrent opportunistic infections, and toxicities from ART. Responses to liposomal doxorubicin can be observed rapidly and dramatically after a few treatments. Recent literature suggests that once the CD4 count is 400 or above and most of the lesions either regress or are asymptomatic, liposomal doxorubicin can be stopped. Further regression occurs, which is likely due to reconstitution of the immune system. Paclitaxel is used as a second-line or alternate systemic therapy, taking care to minimize steroid premedications.

ACKNOWLEDGMENT

The authors wish to acknowledge the editorial comments and inputs from Dr. Carl J. Peterson.

SUGGESTED READINGS

- Amin Mb, Edge SB, Greene FL, et al, eds. *AJCC Cancer Staging Manual*. 8th ed. New York, NY: Springer International Publishing; 2017.
- Jo VT, Fletcher CDM. WHO classification of soft tissue tumors: an update based on the 2013 (4th) edition. *Pathology*. 2014;46(2):95–104.
- Schrama D, Ugurel S, Becker JRC. Merkel cell carcinoma. *Curr Opin Oncol*. 2012;24(2):141–149.
- Von Mehren M, Randall RL, Benjamin RS, et al. Soft tissue sarcoma, Version 2.2016, NCCN clinical practice guidelines in oncology. *J Natl Compr Canc Netw*. 2016;14(16):758–785.

Sample Questions

Questions

Choose the best answer for each question.

1. A 42-year-old woman complains of a mole on her left forearm that has recently changed. She states that the mole has been there “as long as she can remember,” but over the last 6 months, it has gotten larger and darker. She has no other medical problems and takes no medications. She works part-time in a physician’s office. She also worked as a lifeguard during the summers as a teenager. Her 75-year-old father had some skin cancers removed from his face last year that she says “were not the bad kind of skin cancer.” She has no other family history of skin or other cancers. Her physical examination is unremarkable except for a 1.5-cm asymmetrical mole with blue-black colors and irregular borders on the anterior surface of her left forearm. Complete skin examination shows no other suspicious skin lesions and she has no lymphadenopathy. The next most appropriate step in the management of the forearm lesion is
 - A. repeat skin examination in 1 year.
 - B. superficial shave biopsy.

- C. excisional biopsy.
 - D. needle biopsy.
 - E. Moh's micrographic surgery.
2. A 57-year-old man recently underwent a biopsy of a mole on his back below the tip of his left scapula that revealed a 1.5-mm maximum thickness, nonulcerated melanoma. He has a history of hypertension for which he takes a diuretic but has no other medical problems. His physical examination reveals a 2-cm healing back incision without evidence of infection. He has no other suspicious skin lesions or lymphadenopathy. The next most appropriate step in management is
- A. follow-up in clinic in 3 months.
 - B. PET/CT scan.
 - C. wide excision alone.
 - D. wide excision and SLN biopsy.
 - E. Moh's micrographic surgery.
3. A 65-year-old woman presents with an enlarging nontender mass in her right inguinal area. She states that the mass has been present for 3 months. She denies any history of trauma or recent infections. Physical examination reveals a 3-cm firm mass in her right groin over the femoral artery with no overlying skin changes. The rest of her exam is unremarkable. Chest radiograph and complete blood count are normal. Ultrasound reveals a solid mass separate from the underlying vascular structures. An FNA of the mass reveals atypical lymphocytes but no obvious malignancy. The most appropriate next step in diagnosis is
- A. excisional biopsy.
 - B. bone marrow aspiration.
 - C. CT scan of abdomen and pelvis.
 - D. referral to medical oncologist.
 - E. repeat needle aspiration of the mass.
4. A 73-year-old man presents with a mass in his anterior right thigh for the past 4 months. The mass is not tender and he denies any history of trauma to the area. He denies any prior exposure to chemical agents, prior radiation therapy, or a family history of cancer. His physical examination reveals an 8-cm firm mass deep in the anterior compartment of his proximal thigh. There are no overlying skin changes. In addition to MRI of the extremity, the most appropriate next step in management is
- A. excisional biopsy.
 - B. FNA.
 - C. bone scan.
 - D. core biopsy.
 - E. genetic testing for p53.
5. A 53-year-old man who underwent a partial gastrectomy for a GIST tumor 4 years ago complains

of weakness and fatigue for the past 3 months. A CT scan reveals multiple bilobar liver masses, and CT-guided biopsy shows recurrent GIST tumor. Immunohistochemical staining for which of the following is essential for tailoring the patient's subsequent treatment?

- A. p53
- B. CD117
- C. Her2-neu
- D. Carcinoembryonic antigen (CEA)
- E. N-myc

Answers and Explanations

1. Answer: C

The patient presented in this question has a mole that fulfills several criteria (i.e. A, Asymmetry; B, Borders; C, Color; D, Diameter; E, Evolution) to be sufficiently suspicious for melanoma to merit biopsy. There are multiple methods for biopsy of skin lesions and each has its own limitations. The most appropriate next step in the diagnosis of a suspicious mole is excisional biopsy with removal of the entire lesion with a 1-to 2-mm margin of normal skin. Repeat skin examination in 1 year is not consistent with the need for immediate biopsy. Superficial shave biopsy is not the most appropriate method of biopsy of a skin lesion that is suspicious for melanoma because it fails to provide accurate information related to the depth of invasion should the lesion prove to be a melanoma. Microscopic tumor depth of invasion in the skin is an important prognostic factor in the staging of melanoma. Needle biopsy would not be an appropriate method of biopsy of a mole because it does not yield sufficient tissue for the pathologist to determine if the mole is a melanoma. Pathologists prefer removal of the entire lesion so they can examine it in its entirety. Moh's micrographic surgery is a specialized surgical technique to precisely remove a skin cancer with clear margins while healthy tissue is spared. Moh's surgery is relatively expensive but may be indicated in anatomically important areas (eyelid, nose, lips) where sparing normal tissue and local control are important. Moh's is not appropriate in the patient presented in the question because no diagnosis has been made yet, and the preservation of normal tissue is not as important on the forearm as it might be on the face. For more information on this topic, please see the section on Diagnosis under the heading Melanoma.

2. Answer: D

Once a diagnosis of melanoma is made, the next steps in treatment involve (1) addressing the local disease to reduce the risk of local recurrence and (2) determining which patients are at risk for tumor spread to the regional lymph nodes. In the absence of any known metastatic disease, both steps are predicated on an accurate depth of invasion of the primary melanoma. Wide excision is indicated following biopsy, even if the margins of the original excision are free of tumor, to ensure removal of tumor cells outside the borders of the lesion. In addition to addressing the local tumor, the next step in staging involves determining the status of the regional nodes by SLN biopsy. Follow-up alone would not be appropriate in a patient with a melanoma 1.5 mm in depth. PET/CT is used for staging, but the yield is not high enough to justify its use unless the tumor is >4 mm in depth or the patient has known

metastatic disease. As noted in the explanation for the correct answer, wide excision alone is inadequate. Moh's surgery is not indicated for a back melanoma because preservation of normal tissue is not as important as it might be on the face. For more information on this topic, please see the section on Treatment under the heading Melanoma.

3. Answer: A

The presence of a 3-cm firm groin mass in a 65-year-old woman requires a thorough evaluation. She has already undergone an FNA of the mass demonstrating atypical lymphocytes; therefore, the next most appropriate step is complete removal—an excisional biopsy—of the mass for pathologic examination (lymphoma is suspected). Bone marrow aspiration may be indicated after a diagnosis of lymphoma. CT scan of the abdomen and pelvis and medical oncology referral are not indicated at this point until a definitive tissue diagnosis is obtained. Repeat FNA is unlikely to yield any additional information, given the first FNA result showing atypical lymphocytes. For more information on this topic, please see the section on Diagnosis and Staging under the heading Sarcoma.

4. Answer: D

STSs arise from the mesenchymal tissue, and the most common sites in adults are the extremities. The most common presentation is a mass that is increasing in size, and delays in diagnosis are common. Adequate tissue can be obtained by core biopsy. This procedure is best performed using image guidance and it can be done under local anesthesia. Excisional biopsy of STSs disturbs tissue planes and may produce hematomas that compromise definitive resections and may even lead to amputation. FNA biopsy will not yield enough tissue to make an accurate diagnosis and to determine the histologic type and tumor grade. Bone scan would not be appropriate prior to a tissue diagnosis. In the absence of a family history suggestive of Li-Fraumeni syndrome, genetic testing is not indicated. For more information on this topic, please see the section on Diagnosis and Staging under the heading Sarcoma.

5. Answer: B

Unlike other STSs, GIST tumors uncommonly metastasize to the lungs but more frequently spread to the liver and/or peritoneal surfaces. GIST tumors are frequently associated with a mutation in the c-kit gene, which encodes for the expression of CD117 (c-kit protein, a membrane receptor with a tyrosine kinase component) antigen. Recently, imatinib (Gleevec), a tyrosine kinase inhibitor targeting c-kit, has been found to be effective in treating metastatic GIST tumors. People who inherit only one copy of the tumor suppressor gene, p53, have Li-Fraumeni syndrome, which is associated with several tumors, including breast cancer, brain tumors, adrenal cortical carcinoma, acute leukemia, and bone and STSs. Amplification of the Her2-neu oncogene gene or overexpression of its protein product is associated with poor prognosis in breast cancer. CEA is an oncofetal antigen associated with colorectal and other cancers, whereas N-myc is an oncogene that is amplified in neuroblastoma. For more information on this topic, please see the section on Gastrointestinal Stromal Tumor.

Pediatric Surgery: Surgical Diseases of Children

Hayden W. Stagg, Jonathan Meisel, Andreana Butter, and Dan C. Little

PERIOPERATIVE MANAGEMENT OF THE PEDIATRIC SURGICAL PATIENT

Fluids and Electrolytes

Fluid and electrolyte management in pediatric patients must be extremely precise, given the narrow margin between dehydration and fluid overload. Compared with adults, infants and children have greater metabolic demands, and because they turn over body water and electrolytes so rapidly, pediatric patients may undergo rapid, major shifts in body fluid compartments. The immature neonatal kidney has limited concentrating and diluting capacities and therefore cannot be entirely relied upon to compensate for a deficiency or overabundance of fluids and electrolytes. Although a child's need may be estimated according to standard formulas, there is no substitute for frequent adjustments based on careful monitoring of the patient.

Neonates have a significantly greater proportion of total body water than adults because newborns have a larger pool of extracellular fluid (ECF) (Figure 23-1). This fluid compartment is increased further in extremely premature infants (<28 weeks' gestation). At birth, the ECF is even more expanded, and as much as 10% of birth weight is lost during the first week as this surplus water is excreted.

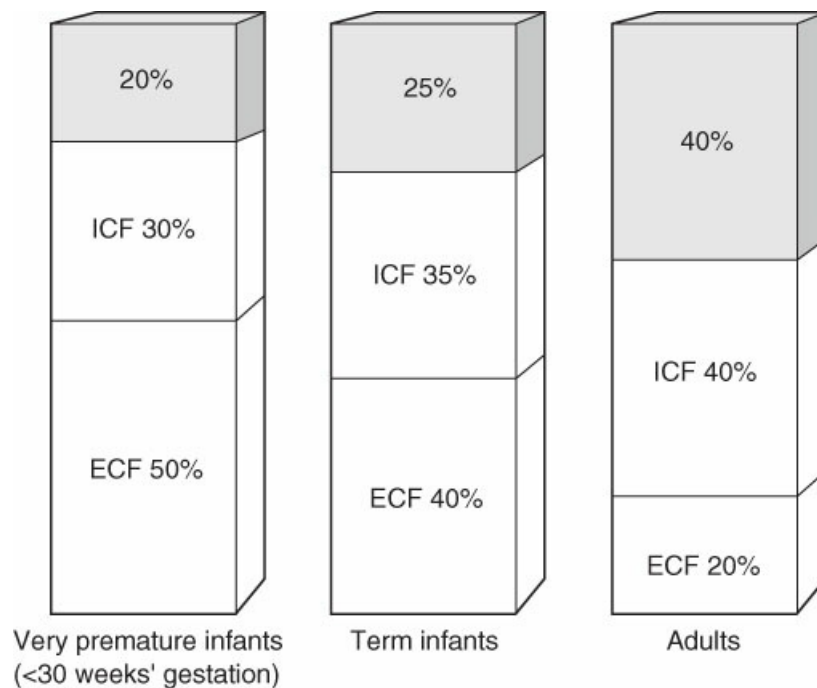

Figure 23-1 Body fluid compartments in very premature infants, term infants, and adults. Unshaded areas show the percentage of body weight as total body water. ECF, extracellular fluid; ICF, intracellular fluid. From Lawrence PF. *Essentials of Surgical Specialties*. 3rd ed. Philadelphia, PA: Lippincott Williams & Wilkins; 2007.)

In calculating fluid and electrolyte requirements for children who cannot receive enteral feeds, the following quantities must be considered:

1. Maintenance requirements;
2. Replacement of preexisting deficits;
3. Replacement of ongoing abnormal losses.

Maintenance Requirements

Maintenance fluids and electrolytes are the quantities that must be provided to compensate for normal renal excretion and insensible losses through the skin and lungs. Table 23-1 provides guidelines for calculating the amounts of water and electrolytes required. In addition, a minimal quantity of glucose is included to provide for some protein sparing and to avoid hypoglycemia. These constituents can all be provided by 5% dextrose (D5%) in ½ normal saline + 20 mEq/L KCl in infants and D5% in normal saline + 20 mEq/L KCl in older children at the infusion rate calculated in Table 23-1. The patient's electrolytes should be monitored closely when there is an extended period of nil per os (NPO) and when there are significant gastrointestinal (GI) fluid losses as in the instance of a bowel obstruction.

TABLE 23-1 Fluids and Electrolytes: Maintenance Requirements

	Weight (kg)	mL/24 hr ^a
Water	≤10	100 mL/kg

	11–20	1,000 + 50 mL/kg for each kg >10
	>20	1,500 + 20 mL/kg for each kg >20
Sodium	3 mEq/kg/d	
Potassium	2 mEq/kg/d	

^aExceptions: (1) Premature infants (<38 weeks' gestation) have increased evaporative losses because of their very thin skin and require up to twice the standard maintenance calculations; (2) fever and various disease states (e.g., sepsis) elevate metabolic rate and increase fluid needs.

Preexisting Deficits

Children with acute surgical illness may have significant fluid and electrolyte deficits from poor oral intake, vomiting, diarrhea, peritonitis, sepsis, burns, or hemorrhage. Intravascular volume must be rapidly restored to maintain adequate tissue perfusion for normal organ function. Most surgical diseases cause isotonic dehydration. Fluid deficits are best corrected empirically in stages, as outlined in Table 23-2.

TABLE 23-2 Fluids and Electrolytes: Replacement of Deficits

Fluid Deficit

Resuscitation stage (for initial rapid correction of isotonic, hypotonic, and hypertonic dehydration): lactated Ringer's solution^a at 20 mL/kg every 10–20 min, with close monitoring, until clinical improvement occurs. Then:

Rapid infusion stage (for isotonic or mild hypotonic dehydration): D5% ½ normal saline at 2× the maintenance dose until the patient is clinically normovolemic.

Sodium Deficit

If significant (Na < 120), correct as: mEq Na required = (130 – serum Na) × 0.6 × weight (kg).

Potassium Deficit

May add up to 40 mEq of KCl to each liter of intravenous fluid.

^aNormal saline may be used instead of lactated Ringer's solution.

Children who are significantly anemic or actively bleeding may require blood transfusions. There is no arbitrary value of hemoglobin below which a transfusion is indicated, and each child must be individually assessed to optimize oxygen delivery. Volumes used for pediatric “units” are typically 10 mL/kg.

For the actively bleeding patient requiring blood product transfusion, a “balanced” transfusion with a ratio of 1:1:1 of packed red blood cells (PRBCs), fresh frozen plasma, and platelets should be used. This massive transfusion protocol has been shown to reduce transfusion-associated coagulopathy and improve outcomes in severely injured patients.

Abnormal Ongoing Losses

Abnormal losses include measurable and immeasurable third-space fluid losses. Measurable losses refer to abnormal external drainage. In the surgical patient, these losses usually arise from the GI tract or from various drainage tubes and are most accurately replaced on a volume-for-volume basis. Gastric drainage is approximated as D5% in ½ normal saline + 10 mEq/L KCl. Alimentary tract losses distal to the pylorus are replaced as lactated Ringer's solution.

Immeasurable third-space losses are fluids and electrolytes that are pathologically sequestered within the

body and are neither in equilibrium nor available to the intravascular space. In children with surgical diseases, such fluid can accumulate in the GI tract from obstruction and inflammation, in body cavities as ascites and pleural effusions, and diffusely as edema from the leaky capillary syndrome that accompanies shock. Operative manipulation can cause edema in tissues as a result of direct trauma. Because third-space losses cannot be measured directly, their intravenous (IV) replacement is approximated. Sequestered fluid is almost always isotonic and is replaced as balanced salt solution. One common approach is to provide for the expected regional fluid loss from operative trauma by running IV fluids at 1.5 to 2 times the maintenance rate for the first 24 hours postoperatively. However, this method may give patients too much free water. It is preferable to administer boluses of isotonic normal saline or lactated Ringer's solution in 10 to 20 mL/kg aliquots as directed by the patient's clinical condition.

The adequacy of IV fluid therapy can be determined only by monitoring the patient's response. Useful parameters are the level of activity, color, skin turgor and temperature, heart rate, and blood pressure. Most helpful is the urine output, which should exceed 1 to 2 mL/kg/hour in infants and 0.5 mL/kg/hour in adolescents. Children who receive fluids solely as IV infusions should have periodic electrolyte measurements.

Nutrition

The well-nourished child who will be eating within a week does not need nutritional support other than the basic fluids and electrolytes, as outlined earlier. On the contrary, if feedings must be withheld longer, if the child is under significant stress, or if the child is premature, enteral or total parenteral nutrition (TPN) may be critical for survival. Compared with adults, growing children have increased nutritional demands but often limited nutritional reserves. When compounded by the increased metabolic requirements imposed by surgical illness, the risks for malnutrition are considerable. Significant consequences of malnutrition include a lack of growth, impaired organ function, immunologic incompetence, and the inability to heal wounds.

Enteral Nutrition

The provision of nutrients through the intestinal tract is ideal. Compared with TPN, enteral feeding is more physiologic, less prone to complications, and far less costly. A lack of enteral feeds leads to atrophy of the intestinal microvilli and to stagnation of the enterohepatic circulation. In critically ill patients, it can also lead to translocation of bacteria across the intestinal mucosa, resulting in sepsis. Even if full enteral feeds cannot be tolerated, the provision of small, "trophic" amounts of enteral nutrition may counterbalance some of these problems. The common enteral feeds used for infants are summarized in Table 23-3.

TABLE 23-3 Enteral Feeding in Infants

Breast milk	The "gold standard"; may be collected and stored for later use in surgical patients
Enfamil, Similac	Commercially available cow's milk formulas
Isomil	Soy-based formula for infants with milk protein allergy or lactose intolerance
Pregestimil, Neocate	Elemental formulas with nutrients in their simplest form; indicated for short-bowel syndrome

Infants should receive at least 150 mL/kg/day of these formulas to obtain 100 to 110 cal/kg/day.

If a baby cannot suck but has an otherwise functional intestinal tract, a small nasogastric or orogastric (OG) tube may be inserted for gavage feedings. Nasojejunal tubes may be used for individuals at high risk for aspiration (e.g., those with delayed gastric emptying or gastroesophageal reflux [GER]). A child who requires prolonged tube feedings is best served by a gastrostomy tube because nasogastric tubes are irritating, are easily displaced, and can promote aspiration. A number of silastic low-profile tubes and buttons are available.

Parenteral Nutrition

Many children with major surgical disorders require TPN while the GI tract is temporarily nonfunctional. All nutrient requirements are supplied intravenously by the administration of carbohydrates, proteins, fats, electrolytes, trace elements, and vitamins. IV nutrition may be infused through either a peripheral or a central vein. Advantages of peripheral venous nutrition are ease of catheter placement and fewer catheter complications. Glucose can be administered peripherally up to a concentration of 12.5%. The rest of the required calories are supplied as emulsified fat. More hypertonic solutions (up to 25% glucose) may be delivered centrally through the superior or inferior vena cava. The glucose infusion rate will need to be calculated daily. The umbilical vein can often be utilized for the first 1 to 2 weeks following birth. Thin, silastic percutaneously inserted central catheters are placed centrally through a percutaneously accessed extremity vein. When peripheral veins are scarce, central access is achieved percutaneously through the subclavian vein, internal jugular vein, or rarely by a cut-down procedure in the neck or groin. A silicone catheter with a tunneled Dacron cuff (of the Hickman or Broviac type) is preferred because it is minimally thrombogenic and tends to resist infection.

The nutritional needs of each child who is receiving TPN are calculated daily and the appropriate solution is prepared. TPN is infused at maintenance fluid rates by an infusion pump. Concentrations are gradually increased over several days until daily requirements are achieved. All children who receive TPN are monitored closely. Weight is recorded daily, and blood is analyzed periodically for glucose, electrolytes, lipids, bilirubin, and liver enzymes.

Mechanical complications are most common with centrally placed catheters. Catheter sepsis is also a major hazard with central catheters, and it can be minimized by scrupulous surgical and nursing techniques. Bacterial contamination is often treated successfully with antibiotics administered through the catheter, whereas life-threatening infections or fungal sepsis usually necessitate catheter removal. Liver damage may occur in any patient who is receiving long-term TPN, but preterm infants are most susceptible. The association of lipids and hepatocyte injury has been well documented, and minimizing exposure to IV lipids and using fish oil-based lipids have shown promise in both preventing and reversing cholestasis and hepatotoxicity. Cholestasis is initially identified by rising serum bilirubin and alkaline phosphatase levels. It usually reverses when TPN is discontinued but may progress to cirrhosis and hepatic failure.

Respiratory Management

Respiratory failure is common in surgically ill children. Infants have high oxygen requirements, are obligate nasal breathers, and depend almost exclusively on their diaphragms rather than on chest wall muscles for air movement. As a result, they have a limited safety margin before respiratory insufficiency develops. Even moderate increases in intra-abdominal pressure can cause respiratory distress.

Endotracheal intubation provides the most secure airway. The size of the tube to be inserted may be estimated from the diameter of the child's external nares or little finger, or for children over 2 years of age, using the formulas $\text{Age (years)}/4 + 4$ for uncuffed tubes or $\text{Age (years)}/4 + 3$ for cuffed tubes. Routine use of capnography and chest x-ray is recommended. To avoid inserting the tube into a bronchus, bilateral equality of the breath sounds must be verified. Difficult intubation may be predicted on the basis of short thyromental distance, a Mallampati score of 3 or 4, micrognathia, and syndromic children with craniofacial asymmetry. In these instances, advanced airway equipment and consultation with pediatric anesthesia are essential.

The two types of mechanical ventilators available are the volume and pressure-modulated varieties. Volume ventilators deliver a preset tidal volume, regardless of pulmonary compliance, and are used in most patients beyond the newborn period. Pressure ventilators deliver breaths up to a preset pressure and are preferred for infants, in whom the very low lung volumes involved compared with the dead space would prevent accurate delivery of a preset volume to the lungs. The ventilator should be adjusted to its lowest possible settings consistent with adequate gas exchange. Oxygen levels must not be excessive, particularly in preterm neonates, who are at high risk for retinal damage and pulmonary toxicity that can lead to bronchopulmonary dysplasia.

Pneumothorax occurs in children who receive positive pressure ventilation and should be suspected whenever there is sudden deterioration in the respiratory status. The diagnosis is confirmed by chest x-ray or ultrasound by looking for the lung slide of the parietal and visceral pleura. Definitive treatment is the placement of an intercostal chest tube, but expeditious needle aspiration can provide immediate relief. When suspecting a tension pneumothorax, a provider should place a chest tube expeditiously and without the delay of a confirmatory x-ray.

High-frequency oscillatory ventilation is an innovation in which very low tidal volumes are directed down the trachea at extremely rapid rates (150 to 900 breaths/minute). When very high ventilatory settings are needed, this technique may allow adequate gas exchange to occur at lower airway pressures than with conventional rates, producing less trauma to the lungs.

Extracorporeal membrane oxygenation (ECMO) is a form of prolonged cardiopulmonary bypass in which gas exchange occurs in an external circuit that contains the patient's flowing blood and is utilized only when all forms of positive pressure ventilation are inadequate. ECMO can provide complete respiratory support, independent of the lungs, and thereby allows the lungs to rest and recover while organ function is well maintained. ECMO is reserved for the most desperately ill infants and children because it requires cannulation of major vessels and systemic anticoagulation. Given the ability to predict mortality, the oxygen index is often calculated as decisions for ECMO cannulation are weighed. Overall survival in newborn infants treated with ECMO is approximately 80%, depending on the cause of respiratory failure. The survival rate for older children and adults is approximately 50%.

Preoperative Evaluation and Preparation

All children who undergo surgery require a careful history and a thorough physical examination, but laboratory studies are not necessary in healthy children undergoing routine procedures. Labs, including complete blood count (CBC), blood type, and cross-matching, and supporting imaging and echocardiogram are ordered for complicated, lengthy procedures. Recent preliminary work is raising concern about worsening

neurodevelopmental outcomes in children undergoing multiple general anesthetics. Thus, when possible, procedures should be grouped and overall operative time minimized.

Children must be in the best possible condition at the time of operation. A child with an upper respiratory infection should have elective surgery postponed 4 to 6 weeks to minimize the chance of intraoperative bronchospasm. A patient who is in shock should be resuscitated as completely as possible before even an urgent operation.

Many operations on infants can be performed on an outpatient basis, starting at 3 months of age for term babies and at approximately 52 weeks after conception for premature infants. Because the respiratory center is immature before that time and there is a risk of apnea after general anesthesia, elective operations should be delayed. After emergency procedures, close postoperative monitoring in the hospital for 24 hours or longer is mandatory.

Preoperative NPO guidelines differ from those of adults and are outlined in Table 23-4.

TABLE 23-4 Preoperative NPO Guidelines for Children	
Type of Feeding	Hours NPO
Clear liquids	2
Breast milk	4
Formula	6
Solids, all else	8

Guidelines will vary by institution.

NPO, nil per os.

Operative Care and Monitoring

The ability to perform major surgery successfully on preterm infants is a recent development and is largely the result of an increased understanding of neonatal physiology and advances in technology. Even extremely premature neonates can be safely brought through surgery, provided that the anesthesiologist is knowledgeable and attentive to their special needs and the surgeon handles the fragile tissues with the utmost gentleness and skill.

Although general anesthesia is used for almost all children who undergo operations, supplementation with regional or local blocks (such as epidural, ilioinguinal/iliohypogastric, penile, and intercostal infusions) can lower intraoperative requirements of potent general agents and diminish postoperative pain and discomfort. Epidural catheters can be left in place for several days.

During the course of an operation, the clinical condition of a small child who is almost completely covered with drapes can change rapidly. The endotracheal tube can become blocked, slip out of the trachea, or migrate down a mainstem bronchus. Close monitoring is essential and should always include an electrocardiogram (ECG), precordial or esophageal stethoscope, blood pressure cuff, temperature probe, pulse oximeter, and end-tidal CO₂ monitor for measurement of the adequacy of ventilation. Additional options can include a urinary catheter and arterial access (usually with an umbilical artery catheter in neonates) for frequent blood

sampling and arterial pressure measurement.

Infants can rapidly become hypothermic in the operating room, leading to greatly increased metabolic demands, peripheral vasoconstriction, acidosis, and even death. Premature infants have a surface area that is up to 10 times that of adults per unit weight and have significant transepithelial water loss because of skin immaturity leading to evaporative heat loss. In addition, they have little subcutaneous tissue for insulation and rely on the metabolism of brown fat for heat generation, which may be rendered inactive by anesthetic agents or depleted by poor nutrition. In the operating room, heat loss is exacerbated because body cavities are exposed and anesthesia abolishes muscular activity and causes vasodilatation. Children are kept warm by adequately heating the operating room, using radiant heaters and warming mattresses, and circulating warm air, covering the extremities and head, and warming all solutions and IV fluids used to prepare them for surgery.

Allowable blood loss is generally 15% to 20% of estimated blood volume, depending on patient stability. Greater losses generally require transfusions with PRBCs.

Postoperative Care and Pain Management

Close monitoring is most essential during the immediate postanesthesia recovery period. Although most children can be extubated at the conclusion of the operative procedure, those who are critically ill or prone to apnea should remain ventilated until stabilized. Following extubation, supplemental oxygen should be given and pulse oximetry monitored to prevent hypoxia.

The most common cause of hypotension or oliguria in the postoperative period is hypovolemia secondary to inadequate resuscitation or third-space losses. A fluid challenge of 10 to 20 mL/kg of isotonic fluid should be given and the clinical response monitored.

Nutrition must be started postoperatively as soon as possible. In many situations, a regular diet may be offered as soon as the child is awake. Following GI surgery or if the child is critically ill, parenteral nutrition should be considered if the anticipated time for resumption of full enteral feeds is greater than a week. Nasogastric tube decompression may avoid gastric distention, which can compromise respiration and lead to aspiration.

Postoperative pain is often inadequately managed because children may be unable to clearly express their complaints. Narcotics should be administered intravenously. Patient-controlled analgesia is a viable alternative for children aged 8 years or older. Because apnea is a concern in children younger than 6 months of age, narcotics should be given only in a carefully monitored setting. Recent studies have shown similar efficacy of combined acetaminophen and ibuprofen when compared with acetaminophen and narcotic combinations. IV acetaminophen is also available for patients unable to take oral medications. Nonsteroidal anti-inflammatory drugs can be used to reduce narcotic dosages and side effects postoperatively. Table 23-5 provides dosages for commonly used analgesics.

TABLE 23-5 Dosages of Local Anesthetics and Analgesics in Children

Bupivacaine (0.5% or 0.25%) with or without 1% epinephrine	Maximum of 3 mg/kg injected intraoperatively (or 0.5 mL/kg of the 0.5% solution)
---	---

Lidocaine	Maximum of 5 mg/kg without epinephrine (or 1 mL/kg of the 0.5% solution)
	Maximum of 10 mg/kg with epinephrine (or 2 mL/kg of the 0.5% solution)
Morphine	0.1 mg/kg intravenously every 1–2 hr
Fentanyl	1–2 µg/kg intravenously every 1–2 hr
Acetaminophen	10–15 mg/kg orally or rectally every 4 hr

Emotional Support

Even the most routine operation is often a major traumatic event for patients and their families. Children between the ages of 1 and 4 years are aware enough to be afraid, although they cannot understand the bewildering events going on around them. Older children and adolescents are particularly fearful of physical injury and mutilation. Parents are often devastated at the prospect of their child having to undergo an operation, with the dread of general anesthesia often superseding that of the operative procedure itself.

Much can be done to alleviate the anxiety of both children and parents. The approach must be individualized, depending on the age of the child and the temperament of the patient and family. Honest and open explanations are best. The child should be included in the discussions and provided with ample opportunity for questions. With the assistance of a child life specialist, videos, booklets, and a facility tour can transform an alien, hostile setting into a familiar, friendly one. Even when procedures are unpleasant or painful, children fare better when they know what to expect. For the parent, an excellent relationship with the surgeon and a clear understanding of the events is important because parents often transmit their own feelings to their children. Informed parents can do much to prepare children at home.

Separation from parents should be minimized. Preoperative workups are usually done before hospital admission, and children should be discharged postoperatively as soon as medically indicated. Parents can remain with their child until the last moment before the child enters the operating room and may be present in the postanesthesia care unit when their child awakens.

In some hospitals, parent present induction has been shown to reduce both patient and parental anxiety and improved overall satisfaction with care.

Premedication, including versed, is often given to allay anxiety and should be administered orally because an injection would defeat its purpose. In the operating room, anesthesia induction in younger patients is performed with a face mask, which can be flavored. Older children can choose between mask and IV induction.

NEONATAL SURGICAL CONDITIONS

Birth defects are the most common cause of perinatal mortality and a major source of morbidity in the United States. In most instances, the etiology of these malformations is unknown and likely results from a combination of genetic and environmental factors. Many of these defects require surgical intervention for either cure or palliation. With the increasing use of antenatal screening modalities, particularly ultrasonography, more anomalies are being discovered in utero. For a limited number of conditions (e.g., hydronephrosis, hydrocephalus, space-occupying lesions of the chest), intrauterine operations may be beneficial, but these are still experimental procedures and are performed in only specialized centers.

Myelomeningocele has been shown to have improved outcomes with fetal intervention, and fetal closure has become a standard-of-care option. Nevertheless, prenatal diagnosis allows for family counseling regarding management of the pregnancy and planning of the timing, mode, and location of delivery. Most importantly, personal relationships can be established between the parents and the healthcare team at an early stage.

Congenital Diaphragmatic Hernia

A congenital diaphragmatic hernia (CDH) is a condition in which the absence of a portion of the diaphragm can lead to life-threatening respiratory compromise. It occurs in about 1:3,300 live births and serves as a prototype for surgical causes of neonatal respiratory distress. As a result of recent advances in management, the survival rate has steadily improved. The opening in the diaphragm can vary in location and size. By far the most common type is the Bochdalek hernia, which is a defect of the posterolateral diaphragm, usually on the left. Morgagni hernias, which are retrosternal defects, do not often present as emergencies in the newborn period.

Embryology

The etiology of CDH is unknown. Embryologically, the extruded midgut normally returns to the abdominal cavity between the 9th and 10th weeks of gestation. If the pleuroperitoneal canal through the posterolateral portion of the diaphragm remains open, the viscera will pass into the chest and compress the developing lungs. The resulting pulmonary hypoplasia and abnormalities of the pulmonary vasculature affect both lungs but are more severe ipsilaterally. The timing and severity of the pulmonary compression determine the physiologic consequences.

Pathophysiology

A CDH causes respiratory distress by a combination of physical compression of the lungs by the herniated viscera, pulmonary hypoplasia, and resultant pulmonary hypertension. Although the mechanical lung compression is relieved by surgery, the pulmonary hypoplasia can be fatal if severe. Pulmonary hypertension results from the abnormally high pulmonary vascular resistance caused by the paucity of pulmonary arterioles and the abnormal vascular reactivity of the vessels that are present. This increased pulmonary vascular resistance causes right-to-left shunting of desaturated blood across the foramen ovale and ductus arteriosus, exacerbating the hypoxemia.

Clinical Presentation and Evaluation

A newborn with a CDH has a variable degree of dyspnea and cyanosis. There are diminished breath sounds on the side of the hernia and a shift of the heart to the opposite side. The abdomen is characteristically scaphoid. The diagnosis is confirmed by a chest x-ray that shows air-filled loops of bowel in the chest (or opacity in the right chest if the liver is involved), loss of the diaphragmatic contour, and mediastinal deviation (Figure 23-2).



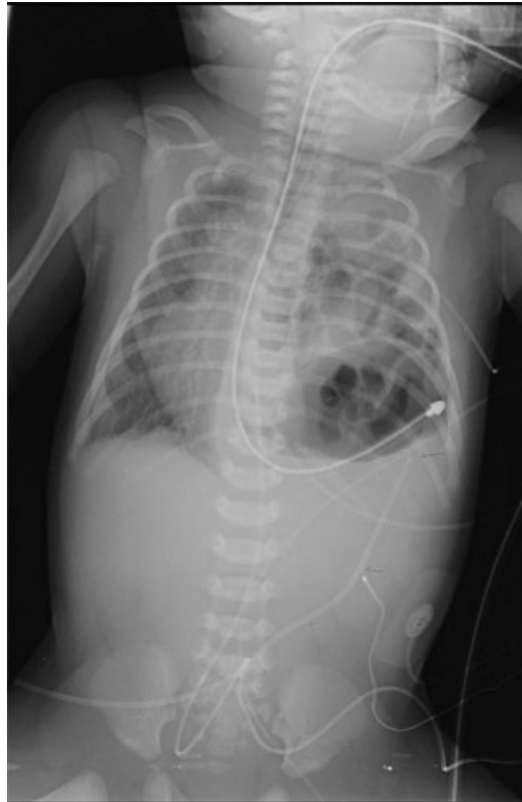

Figure 23-2 Congenital diaphragmatic hernia in a neonate. Intestinal loops and an orogastric tube are seen on the left side of the chest, with mediastinal displacement to the right.

Treatment

Initial resuscitation of a newborn with a CDH includes immediate endotracheal intubation with mechanical ventilation and supplemental oxygenation. Positive pressure ventilation through a face mask is contraindicated because gas will enter the GI tract and further compress the lungs. A nasogastric tube is placed to minimize gastric distension.

The ventilatory management of CDH babies both preoperatively and postoperatively is most critical, as too-high ventilator settings will irreversibly damage the hypoplastic lungs. A strategy of “permissive hypercapnia” and “gentilation” consists of strictly limiting the ventilatory pressures and oxygen concentrations while counterintuitively accepting some degree of hypercarbia and hypoxemia; this method has significantly improved survival. Adjuncts may include the administration of inhaled nitric oxide (a pulmonary vasodilator) and the use of high-frequency ventilation. Finally, if all else fails, ECMO can provide complete respiratory support, allowing time for the pulmonary hypertension to improve while avoiding further lung damage by high ventilator settings.

The timing of the surgical repair of the CDH itself is no longer considered emergent, and there is value in a delay of several days to stabilize the baby and improve the elevated pulmonary artery pressures. The operative approach is usually through the abdomen, although it may also be through the chest cavity. The viscera are reduced and the diaphragmatic defect is closed primarily or, if it is large, with a prosthetic patch.

Increasingly, CDH is being diagnosed by antenatal ultrasound. Delivery is then planned to take place in a specialized center. Although antenatal repair of the defect has not been successful technically, inducing lung

growth by fetoscopic tracheal occlusion or by the administration of pulmonary growth factors is being evaluated in clinical trials. Antenatal measurement of lung-to-head ratio <1.4 portends a worse outcome.

Prognosis

The overall survival of babies with CDH is about 70% to 80% with a combination of permissive hypercapnia, delayed surgery, and the judicious use of ECMO having led to these improved survival rates. Although most survivors have had little disability because the lungs continue to grow postnatally, because more severely affected CDH babies survive, more are showing evidence of long-term problems with pulmonary function, poor growth, and developmental delay. It is paramount that these children undergo long-term follow-up and screening for these potential complications, as well as for recurrence.

Neonatal Thoracic Mass Lesions

Mass lesions in the chest cavity of newborns are infrequent but not rare and may be life threatening. These conditions include congenital lobar emphysema, congenital pulmonary airway malformation (CPAM), pulmonary sequestration, bronchogenic cysts, and foregut duplication cysts. The lesions may be asymptomatic or they may cause symptoms as a result of a primary compressive effect or secondary infection, including chest pain, wheezing, dyspnea, and fever. These malformations are increasingly detected prenatally on ultrasound and then confirmed by postnatal imaging. A computed tomography (CT) scan should be obtained to help delineate the anatomy, but delaying this to 3 to 6 months of age helps with imaging unless the child is symptomatic.

Patients with congenital lobar emphysema (which represents hyperinflation of normal lung tissue) who are not significantly symptomatic may be observed. Other lesions such as extra-lobar sequestrations have also been safely observed, and ongoing debate is present as to which lesions should be resected in the asymptomatic child.

Unborn infants with CPAMs can be risk-stratified on the basis of the size of the lesion. A CPAM volume ratio is calculated on the basis of the volume of the lesion in comparison with head circumference. A value greater than 1.6 portends a worse prognosis, and maternal steroid administration as well as fetal interventions such as thoracoamniotic shunts are potentially beneficial interventions. Fetal resection is performed at specialized centers but is reserved only for cases in which hydrops is present and the gestational age prohibits earlier delivery.

For intralobar lesions, lobectomy is the standard operation, and it can be performed with minimally invasive thoroscopic techniques. Lobectomy is very well tolerated by neonates, and their remaining lung is able to compensate over time such that their future pulmonary function is not compromised.

Esophageal Atresia and Tracheoesophageal Fistula

Esophageal atresia (EA) is a congenital interruption in the continuity of the upper and lower portions of the esophagus (Figure 23-3A). A tracheoesophageal fistula (TEF) is an abnormal communication between the trachea and esophagus (Figure 23-3E). Either condition may occur alone, but they usually appear in some combination (Figure 23-3B–D). The most common pattern is type C, in which the upper esophagus ends blindly and the lower portion communicates with the trachea. Overall, these anomalies are found in 1:4,000

live births.

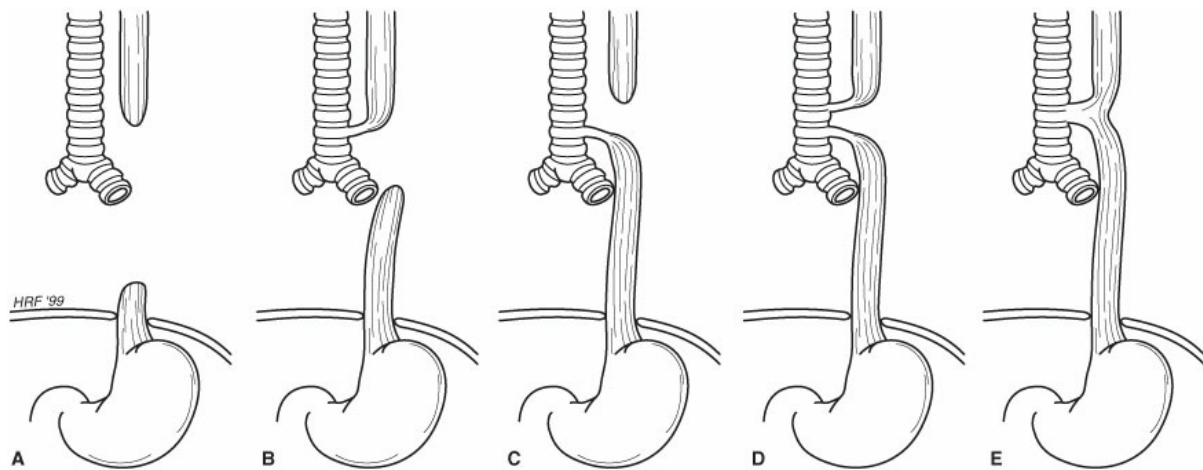

Figure 23-3 Anatomic patterns and approximate percentages of occurrence of esophageal atresia and tracheoesophageal fistula. A, Isolated esophageal atresia (8%). B, Proximal tracheoesophageal fistula (<1%). C, Distal tracheoesophageal fistula (85%). D, Double fistula (<1%). E, “H” type fistula (5%). (From Lawrence PF. *Essentials of Surgical Specialties*. 3rd ed. Philadelphia, PA: Lippincott Williams & Wilkins; 2007.)

Pathophysiology

The etiology of EA and TEF is unknown, but it is believed that the septation process that normally divides the foregut into the trachea and esophagus by the seventh week of gestation is incomplete. In addition, the more rapidly growing trachea may partition the upper and lower esophagus into discontinuous segments. Neonates with EA and TEF often have certain other abnormalities, known as the VACTERL association (vertebral, anal, cardiac, tracheal, esophageal, radial or renal, limb). The presence of an anomaly of any of these structures should prompt a search for others.

Clinical Presentation and Evaluation

An infant with EA, with or without a TEF, immediately chokes and regurgitates with feeding, as the blind-ending upper esophageal pouch rapidly fills. An alert nurse usually notes excessive drooling even earlier because the infant cannot swallow saliva. An attempt should be made to pass an OG tube. Resistance is encountered, and an x-ray confirms that the tip is in the upper mediastinum. Air visualized in the abdomen confirms the presence of a TEF, because an isolated EA is associated with no gas in the GI tract because air cannot be swallowed. A provider may inject 1 to 2 mL of air through the OG tube immediately prior to chest x-ray to delineate the upper pouch.

An isolated TEF, the H-type fistula (Figure 23-3E), is more insidious because the esophagus is patent. These individuals have recurrent aspiration pneumonia, and the diagnosis is established by endoscopy or contrast swallow.

Treatment

Immediate measures are taken to prevent aspiration. The baby is kept with the head elevated to minimize reflux of gastric contents through the fistula into the trachea. To avoid the accumulation of oral secretions, a double-lumen tube is placed in the upper pouch for suctioning. IV fluids and broad-spectrum antibiotics are

administered. Echocardiogram should be performed to evaluate for significant cardiac lesions as well as document the side of the descending aorta.

Most neonates with EA and TEF undergo primary repair, with division of the fistula and anastomosis of the upper and lower esophageal segments through a right thoracotomy, although some surgeons prefer to approach this with thoroscopic techniques. If the infant is extremely premature, has other major illnesses and cannot tolerate a lengthy procedure, or has a long gap between esophageal segments, a staged repair is preferable. In that case, a gastrostomy is performed initially to keep the stomach empty and prevent aspiration. It is subsequently used for feeding after the TEF is ligated. Upper and lower esophageal segments may require several months to grow close enough to permit approximation. Only in rare instances is a colon or gastric interposition necessary to bridge the gap.

Common Complications

Postoperative complications include anastomotic leak, stricture, recurrent TEF, GER, and tracheomalacia. Tracheomalacia is caused by underdevelopment of the cartilaginous tracheal rings and may be manifested by noisy respirations, a barking cough, and apneic spells. When severe, this can require operative correction with aortopexy performed through a left anterolateral thoracotomy. Reflux is especially common and may require subsequent fundoplication.

Prognosis

Most neonates with EA and TEF have excellent results. Mortality is usually limited to those who are extremely premature or have other major anomalies. Long-term follow-up is mandatory, because these children can develop anastomotic strictures, chest wall anomalies, and other complications that can be addressed to improve the quality of life for these patients.

Congenital Gastrointestinal Obstruction

Congenital GI obstruction refers to an obstruction that is present at birth. The site of the obstruction may be anywhere from the stomach to the anus, and it can result from a wide variety of causes. These disorders should be managed with some urgency because the obstructed neonate can rapidly develop fluid and electrolyte derangements, may aspirate vomitus, and can acquire sepsis from perforation of the distended bowel or necrosis from an underlying volvulus.

Clinical Presentation and Evaluation

The clinical manifestations of congenital intestinal obstruction will vary depending on the site of obstruction. The four key signs are listed herewith:

1. **Polyhydramnios.** The fetus swallows 50% of the amniotic fluid daily, which is largely absorbed in the upper intestinal tract. A high obstruction allows this fluid to back up and accumulate in excessive quantities.
2. **Bilious vomiting.** Nonbilious vomiting is common in infants. Bilious vomiting is often pathologic.
3. **Abdominal distention.** Distention develops within 24 hours of birth in distal obstructions, because swallowed air accumulates above the blockage.

4. Failure to pass meconium. Within 24 hours of birth, 95% of term babies pass meconium. A delay may signify obstruction.

If obstruction is suspected, plain x-rays are performed because swallowed air is an excellent contrast material. If a few dilated loops of bowel with air-fluid levels and no distal air can be seen (Figure 23-4), complete, proximal obstruction is diagnosed and no further imaging studies are needed. If the obstruction appears to be partial or is questionable, with some distal air visualized, an upper GI contrast study can be helpful. If many distended loops of bowel are seen, suggesting a distal obstruction, a contrast enema is indicated. Tables 23-6 and 23-7 compare features of the common causes of neonatal upper and lower GI obstruction, respectively.

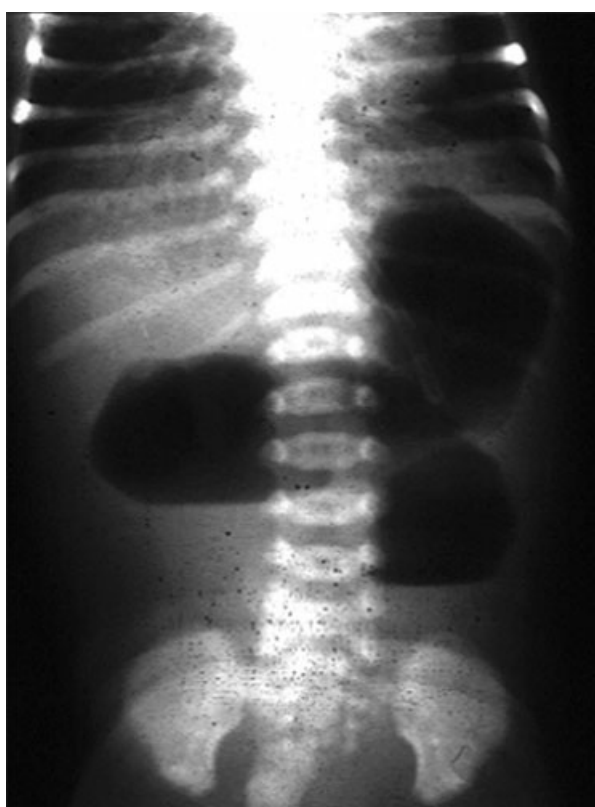

Figure 23-4 Congenital intestinal obstruction. Proximal obstruction (“triple bubble”) from jejunal atresia. Air is visualized in the stomach and proximal jejunum only.

TABLE 23-6 Neonatal Upper Intestinal Obstruction: Differential Diagnosis			
	Pyloric Stenosis	Duodenal Atresia	Midgut Volvulus
Onset of symptoms	1–6 wks	Birth	Any time
Overall appearance	Hungry, dehydrated	Well	Well initially, then acutely ill
Abdominal pain	None	None	+++ (may be none early)
Vomiting	Nonbilious projectile	Bilious	Bilious
Abdominal distention	None	None	+++ (may be none early)

Abdominal x-ray	Large gastric bubble	"Double-bubble" sign	Variable
Upper gastrointestinal study	Narrowed pyloric channel	Complete or partial duodenal obstruction	Duodenal obstruction; "corkscrew" appearance
Ultrasound	Enlarged pylorus	Dilated stomach	Twisted mesentery
Treatment	Pyloromyotomy	Duodenoduodenostomy	Ladd's procedure with or without bowel resection
Urgency of surgery	Minimal	+	+++
Prognosis	Excellent	Good	May lead to short-bowel syndrome or death

TABLE 23-7 Neonatal Lower Intestinal Obstruction: Differential Diagnosis

	Intestinal Atresia	Meconium Ileus	Meconium Plug	Hirschsprung's Disease
Onset of symptoms	Birth	Birth	Birth	Any time (usually infancy)
Association	None	Cystic fibrosis	Prematurity	Trisomy 21
Abdomen	Distended if distal, soft	Distended, doughy feel, visible loops	Distended, soft	Distended, soft
Abdominal x-ray	Dilated bowel loops, air-fluid levels	Dilated bowel without air-fluid levels, "soap-bubble" appearance in right lower quadrant	Moderately dilated bowel loops, air-fluid levels	Dilated bowel loops, air-fluid levels
Contrast enema	Narrow colon, proximal obstruction, and anastomosis	Narrow colon, meconium pellets in distal ileum	Normal colon with meconium plugs	Transition zone usually in rectosigmoid
Treatment	Bowel resection	Contrast enema; laparotomy if unsuccessful	Contrast enema usually therapeutic	Neonatal pull-through procedure
Prognosis	Excellent	Poor (cystic fibrosis)	Excellent	Good

Treatment

Initial management should always include OG tube decompression, IV hydration, and prophylactic antibiotics. The need for and timing of surgery then depends on the nature of the obstruction and the overall condition of the baby.

Duodenal Obstruction

Duodenal obstruction is commonly caused by (1) atresia and (2) malrotation. Most obstructions of this type are distal to the ampulla of Vater, so the vomiting is bilious. Atresia may take several forms, including complete separation of the proximal and distal duodenal segments, stenosis, or a web across the lumen. During fetal development, the duodenal epithelium overgrows and transiently occludes the lumen. Failure of subsequent complete recanalization is believed to account for the various forms of atresia. There is a strong association of atresia with trisomy 21. An annular pancreas is frequently encountered, in which the ventral

pancreatic bud fails to rotate around and become incorporated into the dorsal buds. The two instead fuse around the duodenum, creating a ring effect.

Rotation of the intestine normally occurs in the fetus after the midgut (i.e., the bowel from the duodenum to the transverse colon) has returned to the abdominal cavity from the yolk sac. The vertical midgut rotates 270° in a counterclockwise direction, placing the cecum in the right lower quadrant and the duodenojejunal junction in the left upper quadrant. Subsequently, the ascending and descending colon are fixed retroperitoneally by fibrous attachments that arise from the lateral abdominal wall. In malrotation, this process is incomplete. The cecum is located in the right upper quadrant or remains completely in the left abdomen, and the duodenojejunal junction is located to the right of the midline. This configuration allows the intestine, which is suspended between these closely fixed points, to twist as a midgut volvulus (Figure 23-5A, B). Midgut volvulus may occur at any age in the presence of malrotation but is most common in the first month of life. It is the most dangerous form of intestinal obstruction, potentially progressing to necrosis of the entire midgut if not urgently recognized and corrected.

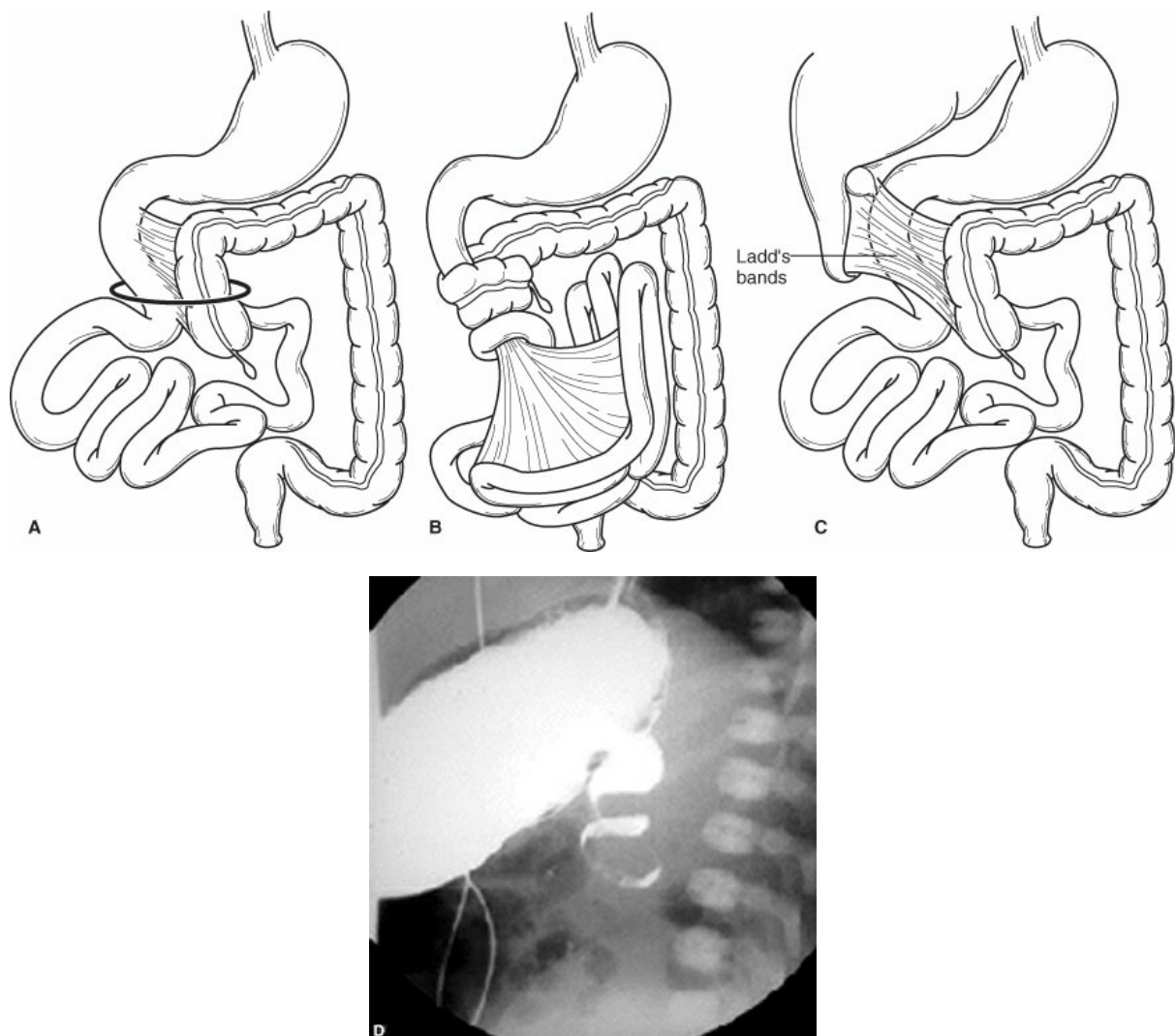

Figure 23-5 A, Congenital malrotation of the intestine with a high cecum and right-sided duodenojejunal junction forming a narrow pedicle. B, The midgut has twisted as a volvulus. C, Ladd's bands can also obstruct the duodenum in malrotation. D, Upper gastrointestinal x-ray revealing a corkscrew of the obstructed

duodenum. (A–C, From Lawrence PF. *Essentials of Surgical Specialties*. 3rd ed. Philadelphia, PA: Lippincott Williams & Wilkins; 2007.)

In infants with malrotation, the peritoneal attachments to the lateral abdominal wall, which normally fix the cecum retroperitoneally, now cross over the duodenum to reach the high, malrotated cecum. These attachments are called Ladd's bands and may be another cause of partial or complete obstruction by compression of the duodenum (Figure 23-5C). An upper GI x-ray will reveal an obstructed duodenum and the presence of distal intestinal gas (Figure 23-5D).

The diagnosis of complete duodenal obstruction can often be seen prenatally with ultrasound and at birth is established by visualizing a “double bubble” on x-ray, because air is present in the stomach and in the proximal, dilated duodenum, but none is seen distally (Figure 23-6). If the obstruction is incomplete, some air will be noted below. This should prompt emergent evaluation with upper GI contrast evaluation to rule out malrotation, or if radiology is unavailable, proceed to laparotomy, because the consequences of a missed volvulus can be disastrous.



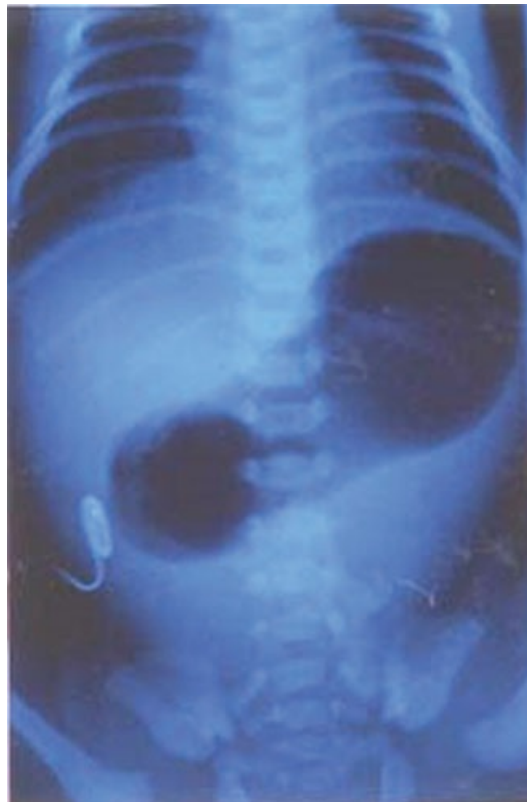

Figure 23-6 Double-bubble” sign in a neonate with duodenal atresia. Air is visualized in the stomach and proximal dilated duodenum only.

If there is no concern for malrotation, true duodenal atresia is an elective operation generally scheduled within a few days following required echocardiogram. For atresia with or without annular pancreas, the obstruction is bypassed through an anastomosis between the proximal duodenal segment and the distal duodenum or a loop of jejunum (a gastrojejunostomy is poorly tolerated in infants). In malrotation, the volvulus (if present) is untwisted, Ladd's bands are divided, and the base of the small bowel mesentery is

widened. Because the bowel must be returned to the abdomen in the nonrotated position, an appendectomy is also performed to avoid misleading presentations of appendicitis. The entire operation (termed a Ladd's procedure) can now be performed laparoscopically.

Small Intestinal Obstruction

Congenital obstruction of the small intestine is usually caused by atresia, meconium ileus, and intestinal duplication. Like its duodenal counterpart, atresia of the small intestine may range from a web across the lumen (Figure 23-7) to complete separation of the intestinal segments. The defects may be multiple. Unlike duodenal atresia, the proposed etiology is an in utero vascular accident, such as a localized twist or intussusception.



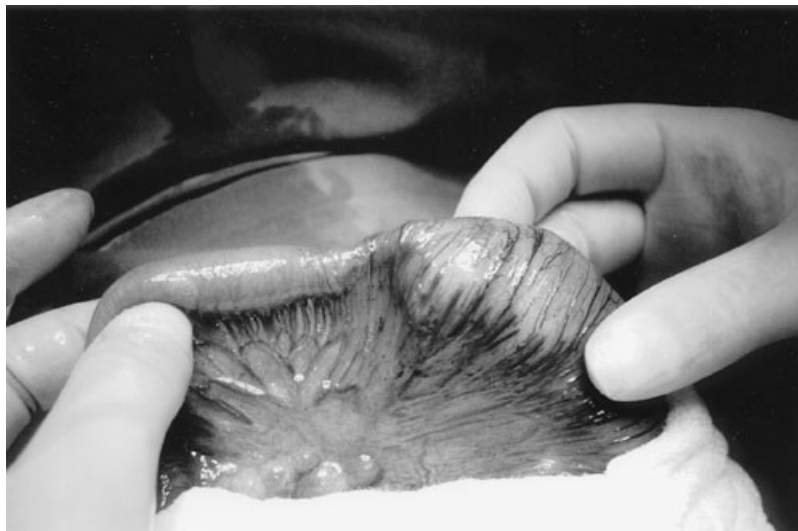

Figure 23-7 Atresia of the small intestine caused by an intraluminal web. A size discrepancy between the dilated proximal and decompressed distal bowel is seen. (From Lawrence PF. *Essentials of Surgical Specialties*. 3rd ed. Philadelphia, PA: Lippincott Williams & Wilkins; 2007.)

Meconium ileus is caused by impaction of sticky, thick meconium in the distal ileum, the narrowest portion of the intestinal tract. It occurs in 15% of infants with cystic fibrosis, from the abnormally viscid enzymes secreted by the pancreatic and intestinal glands. Of note, almost 100% of babies presenting with meconium ileus will have cystic fibrosis. A family history of cystic fibrosis, an autosomal recessive disorder, is suggestive, but is positive in only 25% of patients. X-rays often demonstrate a peculiar foamy appearance of the dilated meconium-filled bowel loops and a lack of air-fluid levels, as the thick meconium is mixed with air and fails to layer out. Calcification on abdominal x-ray indicates that an antenatal perforation has occurred.

Duplications are endothelial-lined cystic or tubular structures adjacent to any portion of the alimentary tract. They are found on the mesenteric side of the normal bowel, usually sharing a common wall and may or may not communicate with the primary lumen. Mucous secretions or stool may accumulate in the duplication, causing it to distend. Obstructive symptoms from pressure on neighboring bowel or localized volvulus may appear during or after the neonatal period.

Atresias and duplications are managed surgically by resection and primary anastomosis. Meconium ileus can frequently be treated nonoperatively with diatrizoate (Gastrografin) enemas. Gastrografin is a radiopaque

fluid with a very high osmolarity that causes fluid to be drawn into the bowel lumen. The sticky meconium is hydrated and may be spontaneously evacuated. IV fluids must be infused during the procedure to avoid systemic hypovolemia. If the obstruction persists or if there is evidence of perforation, surgery is mandatory.

Colon Obstruction

Congenital colorectal obstruction may be caused by (1) Hirschsprung's disease, (2) a meconium plug, (3) neonatal small left colon syndrome, and, rarely, (4) atresia.

Hirschsprung's disease is a disorder in which ganglion cells of the parasympathetic nervous system are absent from the wall of the distal intestinal tract. Embryologically, these cells migrate from the esophagus to the anus. In Hirschsprung's disease, ganglion cells are arrested in their descent or development. The transition zone between the narrow aganglionic distal bowel and the dilated normal proximal bowel is usually in the rectosigmoid colon but can occur anywhere, with the entire colon or even the small intestine being aganglionic. The aganglionic bowel is not capable of normal peristalsis, producing a functional obstruction at the transition zone. The condition may first present in the newborn as a lower bowel obstruction or later in childhood as severe chronic constipation. A contrast enema usually demonstrates the transition zone (Figure 23-8), and anorectal manometry will show absence of the internal sphincter relaxation reflex. A suction rectal biopsy will confirm the absence of ganglion cells and can be augmented by staining for acetylcholinesterase, which is increased with hypertrophied nerves as well as for calretinin, which in the context of Hirschsprung's will show absence of staining. This can be performed at the bedside of neonates, typically up to about 6 months of age.



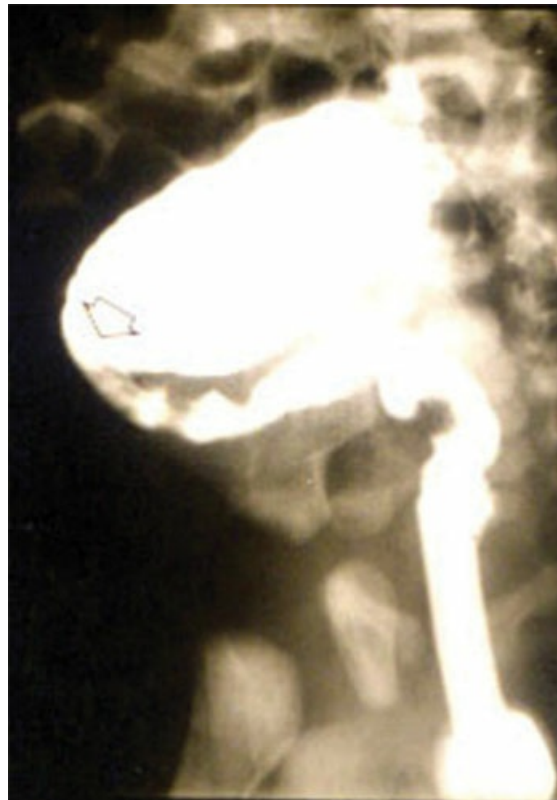

Figure 23-8 Infant with Hirschsprung's disease. Barium enema shows the transition zone (*arrow*) between the distal aganglionic rectum and the dilated proximal colon.

The treatment for Hirschsprung's disease is resection of the diseased segment of aganglionic colon, which can be performed with laparoscopic assistance or completely transanally. Historically, a colostomy was performed after confirming the level of aganglionosis and a staged pull-through procedure was performed; however, this is rarely necessary. Initial management with antibiotics and rectal irrigations helps avoid the complication of Hirschsprung's associated enterocolitis and allows for a single-staged definitive surgery when the child has grown and is nutritionally optimized.

Children with Hirschsprung's disease may develop a severe enterocolitis, with dehydration, peritonitis, and sepsis. This may be the first manifestation of the disease, or it may even occur after surgery. Treatment of Hirschsprung's enterocolitis must be prompt with IV fluids, antibiotics, and colonic irrigations.

Meconium plug and small left colon syndrome are functional causes of large bowel obstruction, likely caused by transient motility disturbances of the immature colon. Meconium plugs frequently occur in premature babies, whereas small left colon syndrome is most common in infants of diabetic mothers. A contrast enema is generally both diagnostic and therapeutic. Babies are usually normal after treatment, but subsequent testing for Hirschsprung's disease or cystic fibrosis may be indicated because both are diagnoses of exclusion.

Anorectal Malformations

Anorectal malformations (imperforate anus) represent a spectrum of disorders in which the rectum fails to reach its normal perineal termination. When the rectum ends above the levator muscles, the malformations are classified as high, and when it passes through these muscles, the malformations are low. High lesions are more frequent in males and low ones in females.

Pathophysiology

Although the rectum may end blindly in both types of defects, it usually terminates in an anterior fistulous tract. In high anomalies, the fistula communicates with the urethra or bladder in males (Figure 23-9A) and with the vestibule of the vagina in females. A true rectovaginal fistula in a female is rare, and potentially represents a cloaca (Figure 23-9C). In low malformations, the fistula drains externally in both genders, anterior to the normal anal site (Figure 23-9B, D). Imperforate anus is part of the VACTERL association (see section on Esophageal Atresia and Tracheoesophageal Fistula) and associated abnormalities, particularly genitourinary, frequently occur.

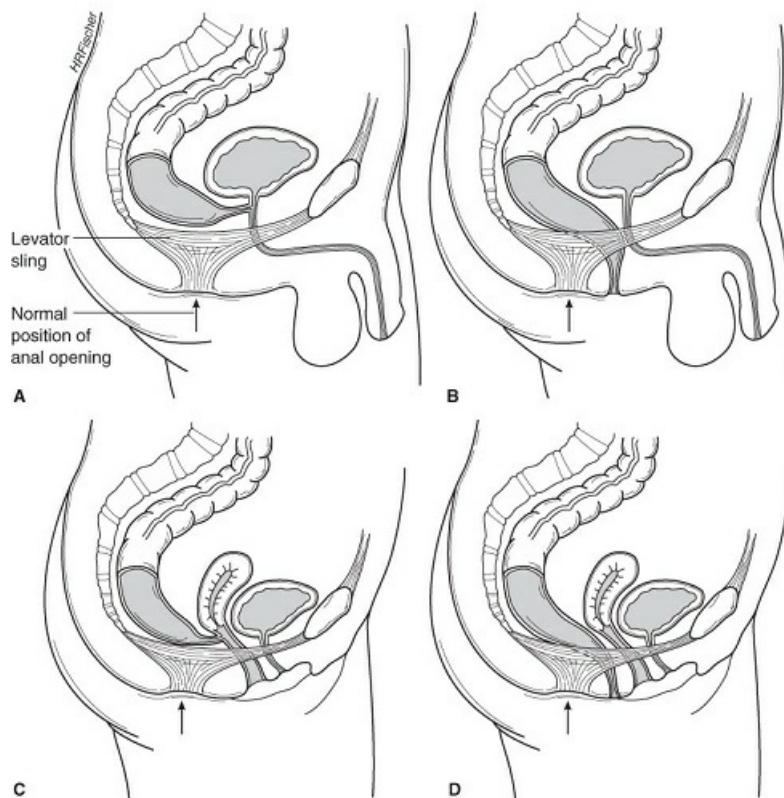

Figure 23-9 Congenital anorectal malformations. A, A boy with a high defect and a rectourethral fistula. B, A boy with a low defect and an anoperineal fistula. C, A girl with a high rectovaginal fistula. D, A girl with a rectovestibular fistula. The normal location of the anal opening should be at the external sphincter (*arrows*). (From Lawrence PF. *Essentials of Surgical Specialties*. 3rd ed. Philadelphia, PA: Lippincott Williams & Wilkins; 2007.)

Clinical Presentation and Evaluation

The diagnosis of an imperforate anus is usually obvious on inspection. Either no perineal opening exists (Figure 23-10) or a fistula may be visible. In males, the external fistula is usually a small opening in the anterior perineum or as far forward as the scrotal raphe. Females may also have an external fistula draining into the anterior perineum, or else into the posterior vulva behind the hymen. A single perineal orifice in a female signifies a cloaca, where the rectum, vagina, and urethra all open into one common chamber.



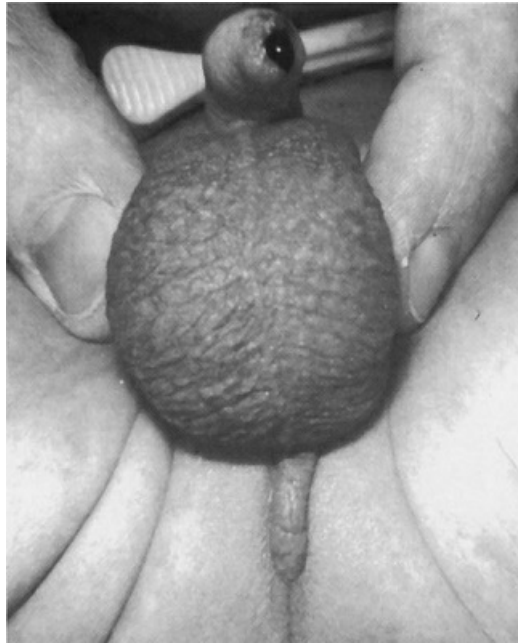

Figure 23-10 A newborn boy with a high anorectal malformation and a rectourethral fistula. The perineal opening is absent, and meconium is seen at the urethral meatus. (From Lawrence PF. *Essentials of Surgical Specialties*. 3rd ed. Philadelphia, PA: Lippincott Williams & Wilkins; 2007.)

The management of babies with high and low anorectal malformations differs considerably, and it is therefore essential to distinguish between them. The presence of an external fistula *usually* signifies a low lesion. In the absence of a visible fistula, most lesions are intermediate or high. If the level of the rectal termination is not clear, an “invertogram” is traditionally performed. The baby is held prone and head-down, and if on lateral x-ray air in the rectum rises to within 1 cm of the perineal skin, the lesion is low; if not, it is likely high. The invertogram is being replaced by ultrasound, CT, and magnetic resonance imaging (MRI) to identify the level of the rectum more precisely.

Treatment

Continence normally depends on the coordinated actions of the external sphincter, internal sphincter, and levator muscles. Because the levators are the most important, infants with low lesions in which the bowel descends normally within the levator sling have an excellent functional outlook. A fistula only slightly anterior to the normal anal location (anterior anus) can often function normally and may therefore be left alone. Otherwise, a perineal anoplasty can be performed to establish an adequate communication between the rectum and the perineum, at the center of the external sphincter. This operation may be done in the newborn period or later, if the external fistula can be dilated sufficiently to permit the passage of stool.

Infants with intermediate and high malformations traditionally require an initial colostomy. Over the next several months a pull-through procedure is performed, in which the rectum is mobilized, brought through the center of the levator sling, and anastomosed to the perineum. Although various types of pull-throughs have been described, the Peña operation, in which all the muscles are divided posteriorly in the midline, has become the standard because of the excellent visualization that is obtained. More recently, a laparoscopic-assisted approach has been advocated, with or without the use of a protective colostomy. The laparoscopic

approach is especially helpful in high forms, because this allows better visualization of the fistula and complete mobilization of the rectum.

Prognosis

The functional prognosis for these children is mixed. Those with low lesions achieve excellent continence, although they often suffer from constipation and may require daily laxatives. Children with high anomalies often have difficulty toilet training, and the majority have at least occasional soiling. These patients often require a structured bowel management program, including daily enemas to achieve “functional continence.”

Necrotizing Enterocolitis

Necrotizing enterocolitis (NEC) is an acquired ischemic necrosis of the intestine in neonates. It is primarily a disease of premature infants, but occasionally occurs in full-term babies. It is the most common indication for emergency surgery in neonates and is a major cause of death in premature infants who survive the first week of life.

Pathophysiology

NEC initially affects the mucosa but can extend to full-thickness injury and perforation. The precise pathogenesis of NEC is not clear but almost certainly involves an interaction between environmental stressors and unique responses of the GI tract of premature infants. A number of conditions have been shown to increase the incidence of NEC, and all are related to a reduction in the perfusion of the GI tract. Many types of bacteria are associated with NEC, including gram-positive and gram-negative aerobes and anaerobes. NEC is most common in babies who have already been fed, because feedings act as a substrate for bacterial proliferation in the intestinal tract. The ileocecal region is most often affected, but any portion of the GI tract may be involved.

Clinical Presentation and Evaluation

Clinical signs of NEC are initially nonspecific and may consist of lethargy, feeding intolerance, temperature instability, and apnea. GI manifestations follow and include vomiting, bloody stools, and abdominal distention, and tenderness. Full-blown sepsis may supervene.

Abdominal x-rays may be nonspecific and show only dilated, air-filled loops of bowel. Pneumatosis intestinalis, the radiographic appearance of intramural gas produced by enteric organisms, is pathognomonic for this disease. Portal venous air may be seen when the intraluminal gas enters the venous drainage system of the GI tract. Laboratory findings are consistent with a systemic infection and include positive blood cultures, leukocytosis or leukopenia, thrombocytopenia, and acidosis.

Metabolic derangements, including positive blood culture, acidosis, bandemia, thrombocytopenia, hyponatremia, hypotension, and neutropenia, should be followed, and the presence of three of these factors predicts a clinical trajectory that could necessitate surgery.

Treatment

Most babies with NEC recover with medical management and do not need surgery. The goals of treatment are to maximize perfusion of the intestine and treat the infection. Fluid resuscitation is undertaken to restore

intravascular volume, an OG tube is inserted to decompress the intestinal tract, broad-spectrum antibiotics are administered, and the infant is observed closely. Indications for surgery are intestinal perforation and full-thickness necrosis. Perforation is usually identified by the presence of pneumoperitoneum (free air) on x-ray (Figure 23-11A, B). Full-thickness necrosis without perforation and perforation without free air on x-ray are difficult to diagnose but are suggested by systemic signs of progressive sepsis (e.g., worsening cardiorespiratory function, increased fluid needs, thrombocytopenia) or physical findings of peritonitis (tenderness, guarding, erythema, or edema of the abdominal wall). In equivocal cases, paracentesis that yields peritoneal fluid containing intestinal contents or bacteria strongly suggests bowel necrosis. Surgical therapy usually consists of a laparotomy in which the entire intestine is inspected (Figure 23-11C), and all areas of necrosis are resected. The ends of the viable bowel are usually exteriorized as stomas, but a primary anastomosis may be performed if the disease is limited and the patient is otherwise stable. Alternatively, extremely small (<1,000 g), critically ill infants have been treated initially by the insertion of Penrose drains through a minilaparotomy, which can be performed at the patient's bedside (Figure 23-11D). The patient is followed closely and laparotomy is undertaken if the clinical condition fails to improve.



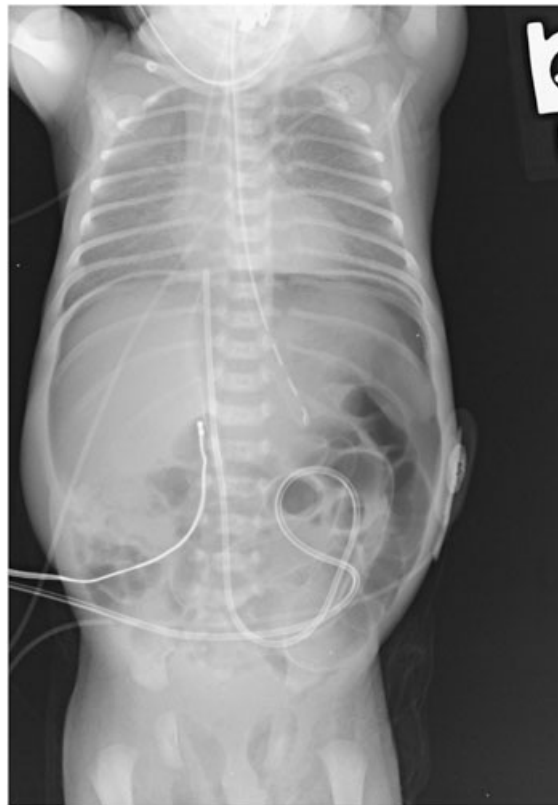

A



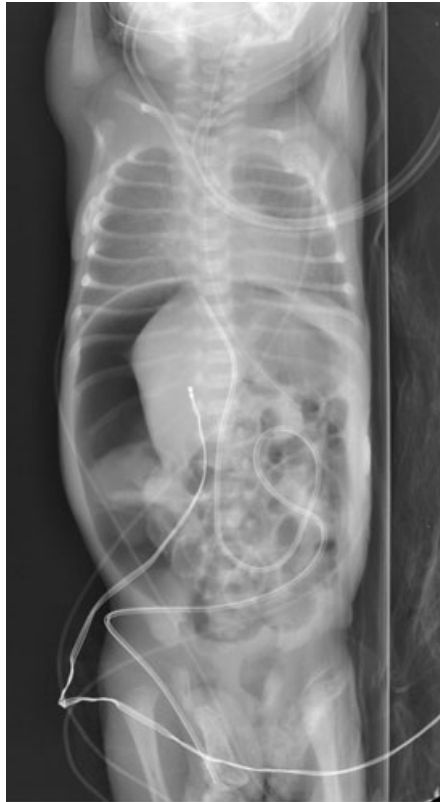

B



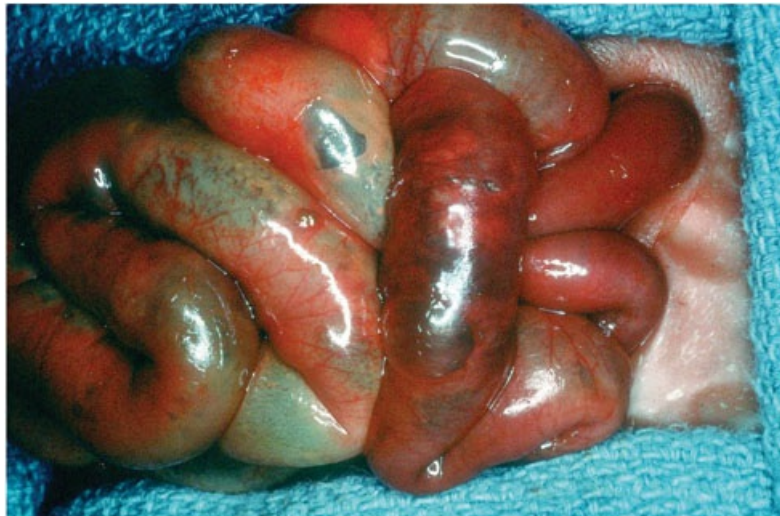

C



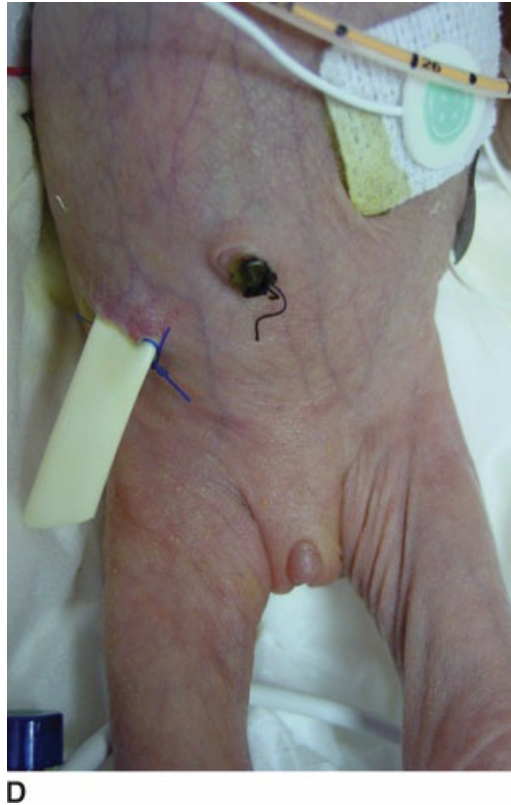

Figure 23-11 A premature infant with necrotizing enterocolitis and pneumatosis intestinalis. A, The “football sign” of massive pneumoperitoneum. B, Left lateral decubitus in the same patient. C, Intraoperative photograph revealing patchy ischemia. D, A premature infant treated with bedside Penrose drain.

Prognosis

The overall survival rate of babies with NEC is 80%. In those who require emergency surgery, the survival rate is 50% to 80%. Of those who are initially treated successfully nonoperatively, 10% later have a stricture and require an operation for intestinal obstruction.

Short-Bowel Syndrome

Short-bowel syndrome (SBS) occurs when there is insufficient small intestine to digest and absorb essential nutrients for growth and development. The incidence is increasing because more infants and children are surviving following the loss of massive lengths of small intestine from conditions such as NEC, midgut volvulus, and long-segment Hirschsprung’s disease. The severity depends not only on the absolute length of the remaining small intestine but also on the age of the child, the particular portion of small bowel remaining, the presence of an ileocecal valve and colon, and the degree of adaptation that has occurred. Although the term infant normally has 200 to 250 cm of small intestine, survival without IV nutrition has eventually been attained with as little as 15 to 20 cm with an ileocecal valve and 40 cm without one.

Malabsorption, along with the malnutrition and diarrhea that result, is primarily caused by the loss of mucosal absorptive surface and a decrease in transit time through the foreshortened GI tract. These problems may be compounded by an osmotic and secretory diarrhea that can be produced by insufficient absorption of digestive enzymes, fermentation of undigested sugars by colonic bacteria, the irritative effect of unabsorbed

bile salts, and acid hypersecretion by the stomach due to elevated gastrin levels. Other major complications of SBS are sepsis from translocation of intestinal bacteria and liver failure. Fortunately, adaptation occurs over time as the intestine lengthens and dilates, villi hypertrophy, and transit time decreases. The ileum is more capable of undergoing adaptation than is the jejunum. In addition, the use of newer formulations of parenteral nutrition (e.g., Omegaven, SMOF) not metabolized by the liver has resulted in a significant decrease in liver failure, allowing children to receive sufficient parenteral calories for lengthy periods of time.

Treatment of SBS is primarily a delicate balancing act between IV and enteral feedings. Elemental formulas are employed initially and are often better absorbed when administered continuously than by bolus. These enteral feeds are gradually increased as adaptation occurs and are slowly transitioned to more complex formulas. Medications may also be beneficial and can include drugs to reduce intestinal motility (e.g., loperamide, diphenoxylate); drugs to decrease gastric secretion (histamine-2 blocking agents such as ranitidine or proton pump inhibitors such as omeprazole); cholestyramine to bind bile salts; somatostatin to decrease biliary, pancreatic, and intestinal secretions; and antibiotics to inhibit bacterial overgrowth.

The goals of surgical therapy, employed when medical management and intestinal adaptation fail, are as follows: re-establish intestinal continuity, eliminate stasis, and increase effective absorptive surface. Finally, if all other measures prove unsuccessful in managing SBS, particularly when accompanied by liver failure, intestinal transplantation should be considered.

Neonatal Jaundice: Biliary Atresia and Choledochal Cyst

Neonatal jaundice is usually caused by physiologic indirect hyperbilirubinemia and is self-limited. A direct bilirubinemia of more than 2 mg/dL that persists for more than 2 weeks warrants further investigation.

Pathophysiology

Biliary atresia is a progressive inflammatory obliteration of unknown etiology that may affect part or all of the biliary ductular system. Infantile choledochal cysts, which usually consist of rounded, cystic dilations of the common bile duct with distal narrowing, producing biliary obstruction, may be another manifestation of the same disease. The incidence of these disease processes is significantly increased in individuals of Asian descent.

Clinical Presentation and Evaluation

An infant with biliary atresia has progressive jaundice during the first several weeks of life. The stools are pale, the liver is usually enlarged, and levels of serum conjugated bilirubin, alkaline phosphatase, and other liver enzymes are elevated. Choledochal cysts may present in a similar fashion, although the typical presentation would be later in life with pancreatitis. Also, these lesions are increasingly identified on prenatal imaging. Other causes of neonatal jaundice include TORCH (toxoplasmosis, rubella, cytomegalovirus, and herpes) infections, α_1 -antitrypsin deficiency, galactosemia, and TPN or hypoxic injury to the liver. The usual evaluation includes ultrasound and hepatic scintiscan. Ultrasonography and magnetic resonance cholangiopancreatography can identify a choledochal cyst, and the demonstration of bile flow into the duodenum on the scintiscan excludes the diagnosis of biliary atresia. A percutaneous liver biopsy may also be helpful.

Treatment

If biliary atresia is not excluded in the evaluation of persistent direct hyperbilirubinemia, a laparotomy is performed, the hilum of the liver is inspected, and a cholangiogram is performed. The finding of a patent biliary system excludes the diagnosis of biliary atresia. If biliary atresia is confirmed, a Kasai portoenterostomy is performed. This procedure involves the excision of the atretic extrahepatic biliary system with creation of a jejunal conduit for bile drainage from the fibrous-appearing tissue in the hilum of the liver that contains microscopic biliary ductules. Success after this procedure is greatest if it is performed before the child is 60 days of age. In the usual case of choledochal cyst, the cyst is excised and the biliary system is reconstructed either by anastomosing a defunctionalized bowel loop to the proximal hepatic ducts or by direct connection of the hepatic duct to the duodenum.

Prognosis

The success of the Kasai operation depends on the age of the patient, the diameter of the microscopic hepatic ductules, and the severity of hepatic fibrosis. Recurrent postoperative cholangitis is common and results in a progressive deterioration of hepatic function. Portal hypertension with esophageal varices may develop even with the restoration of bile flow.

Approximately 30% of infants ultimately do well after portoenterostomy and do not require additional surgery. Liver transplantation is the other available therapy and is generally reserved for patients with severe hepatic fibrosis at presentation or progressive liver disease. Infant livers are rarely available, so segments from adult donors are used. In contrast to the prognosis for patients with biliary atresia, the prognosis for patients who undergo excision of choledochal cysts is excellent. Unresected choledochal cysts have significant potential for cholangiocarcinoma.

Abdominal Wall Defects: Omphalocele and Gastroschisis

Omphalocele and gastroschisis are congenital defects of the abdominal wall through which the abdominal contents variably protrude externally. The incidence of gastroschisis is reported to be between 1:2,000 and 1:3,000 live births, with increasing frequency. Omphalocele occurs in approximately 1:5,000 live births. Although these conditions are in many ways similar, there are important differences.

Embryology

The abdominal wall is formed by four folds, the cephalic, the caudal, and two lateral folds, that converge ventrally to form a large umbilical ring surrounding the umbilical cord vessels and yolk sac. During development, the ring contracts to close the abdominal wall. Between the 5th and 10th weeks of gestation, the rapidly growing intestine is extruded out of the umbilical ring and into the yolk sac. It then returns to the abdominal cavity, where it undergoes rotation.

Pathophysiology

An omphalocele results when the lateral folds do not close and the extruded viscera remain in the yolk sac. Gastroschisis may be caused by an in utero perforation of the developing abdominal wall at the point where one of the paired umbilical veins undergoes atrophy, an area of relative weakness; alternatively, there is evidence that gastroschisis may be produced by the antenatal perforation of a small omphalocele sac.

Clinical Presentation

Babies with an omphalocele have an opening in the center of the abdominal wall and the protruding viscera are covered by a translucent membrane (Figure 23-12). The umbilical cord inserts into the center of the omphalocele sac. In babies with gastroschisis, the opening is lateral to the umbilical cord, usually to the right (Figure 23-13A). The exteriorized viscera are not covered by a membrane and often become thickened and edematous. In both conditions, the size of the defect and the amount of protruding viscera are variable.



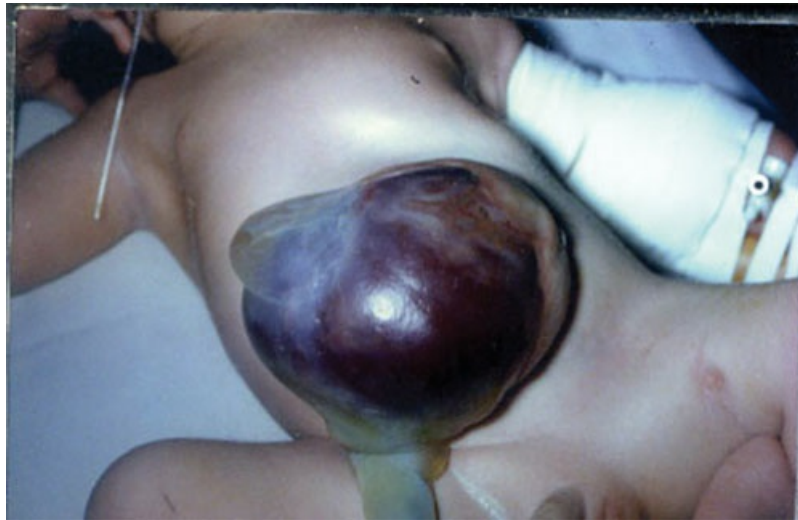

Figure 23-12 A large omphalocele that contains visible loops of intestine. The umbilical cord arises from the intact sac.

Babies with an omphalocele have a high incidence of associated congenital anomalies, including chromosomal defects. In contrast, the only associated disorder noted with increased frequency in babies with gastroschisis is intestinal atresia. These atresias are probably caused by in utero compression and vascular compromise of the bowel against the rim of the abdominal defect.

Treatment

Immediately after birth, infants with abdominal wall defects are at risk for fluid and heat loss from the exposed viscera. The viscera should be kept moist with saline and the abdomen should be wrapped in plastic. IV fluids and broad-spectrum antibiotics are given, and nasogastric decompression is instituted. In babies with gastroschisis, the viscera should remain on top of the baby or the baby turned on his or her side to avoid kinking the vascular supply of the protruding bowel. Cyanosis of the viscera mandates immediate enlargement of the defect at the bedside.

Babies with gastroschisis require emergency surgery to replace the viscera in the abdomen and close the defect. If the abdominal cavity is too small to allow primary closure without undue tension, a prefabricated silo is used to protect the bowel because a provider gradually reduces the bowel over the next week (Figure 23-13B). A preformed spring-loaded silo is also available for this purpose. The silo is manually compressed daily to gradually reduce the viscera and expand the abdominal cavity. Increasingly, babies are being treated with immediate reduction with coverage of the defect with the umbilical cord. The umbilical cord is then secured in place with steri-strips, and a dressing applied. No sutures are applied, and this can be accomplished at the

bedside without the baby ever requiring anesthesia. The defect can completely close with this technique.



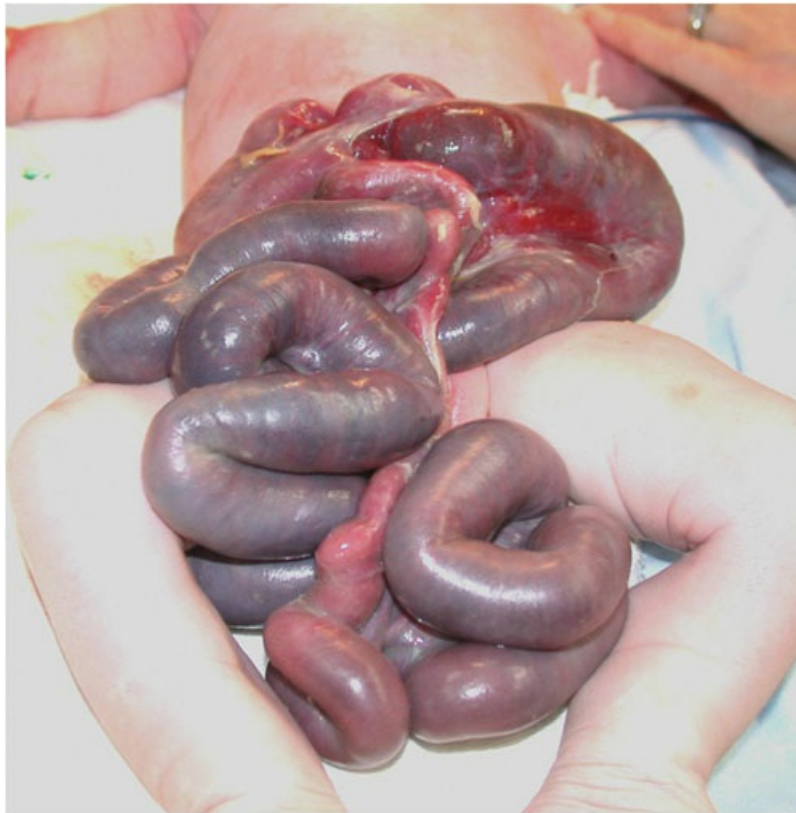

A



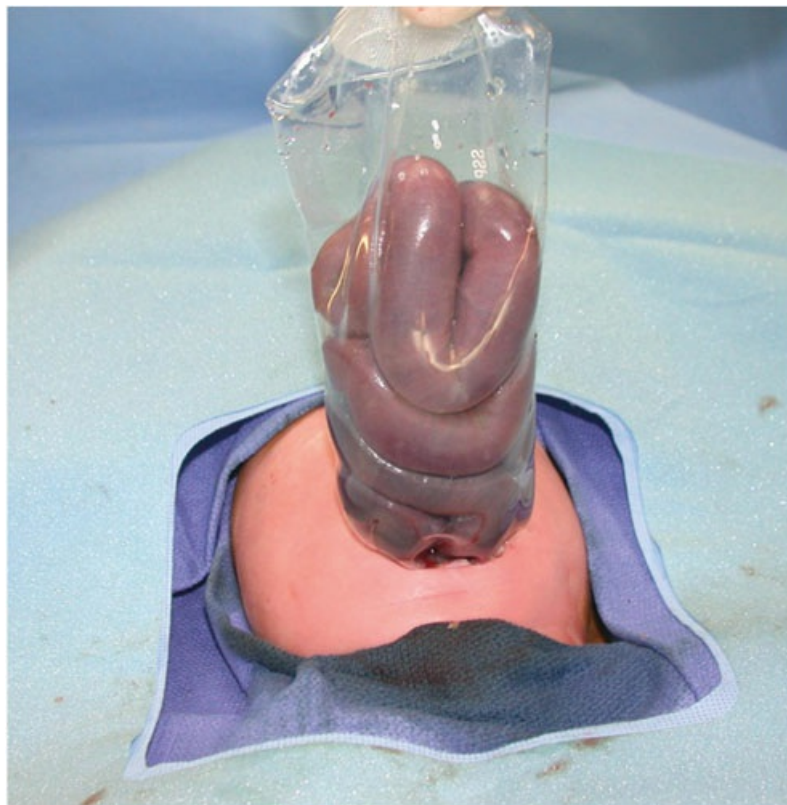

B

Figure 23-13 A, Gastroschisis, with exteriorized intestine that is not covered by a sac. B, Bowel secured in

prefashioned silo placed at the bedside.

An omphalocele is treated in a similar fashion, except that surgery is not so emergent and time can be taken to evaluate associated anomalies. In cases of severe associated malformations or prohibitive operative risks, the omphalocele sac can be painted with an antiseptic (e.g., silver sulfadiazine [Silvadene] or povidone iodine). The sac eventually epithelializes and contracts, leaving a ventral hernia that can be repaired electively.

Atresias associated with gastroschisis are best repaired after the swelling and inflammation subside (Figure 23-14). Recovery and enteral autonomy may be prolonged.



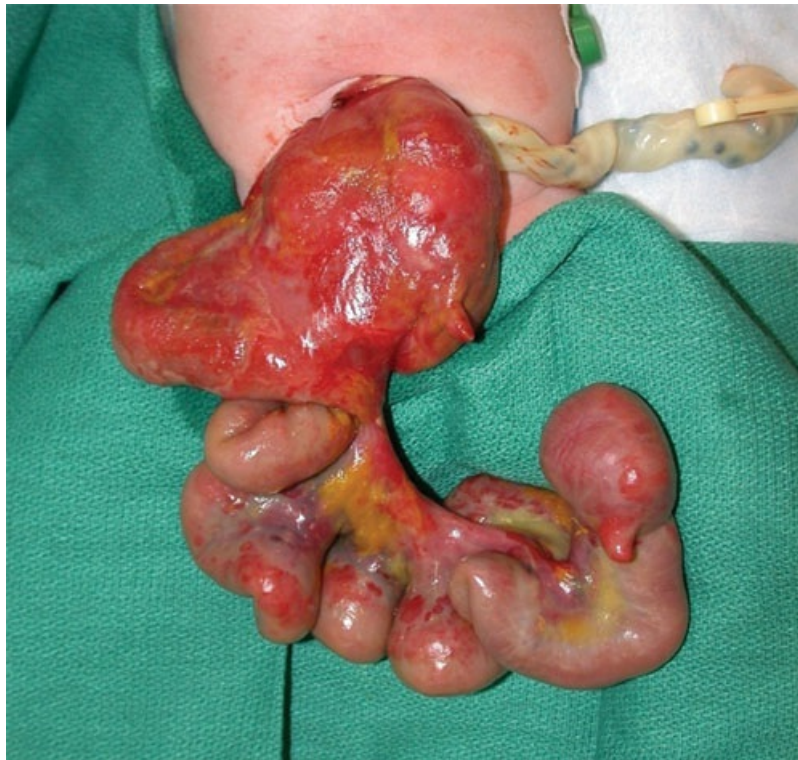

Figure 23-14 Complicated gastroschisis with intestinal atresia and short-bowel syndrome. Note that the defect is to the right of the umbilical cord.

Prognosis

Infants with gastroschisis may have prolonged intestinal dysfunction after surgery as a result of chronic inflammation of the exposed bowel. However, the long-term outlook is generally good. The ultimate prognosis for babies with omphaloceles is usually related to any associated anomalies that may be present.

Circumcision

Circumcision, among the oldest surgical procedures known, is the most frequently performed operation on males in the United States. Although approximately 90% of boys in the United States undergo neonatal circumcision, routine circumcision is performed in only 32% of boys in Canada, 15% in Australia, and rarely in Europe. Circumcision remains a controversial topic, even within the medical profession. The American Academy of Pediatrics, in its updated 2012 policy statement, endorsed neonatal circumcision, stating that the risks were outweighed by the benefits, including prevention of urinary tract infections, reduced risk of penile

cancer, and reduced transmission of some sexually transmitted infections. Other notable organizations, including the Canadian Pediatrics Society (2016), have warned that risks outweigh the benefits in routine neonatal circumcision. Effective analgesia, such as a penile nerve block, is strongly recommended for the procedure.

The prepuce, or foreskin, completely covers the glans, except for a small opening at the urethral meatus. The undersurface of the foreskin is fused with the glans at birth with congenital adhesions, and it is not until later in childhood that the foreskin is fully retractable. In uncircumcised boys, attempts at retraction should be avoided until 2 to 3 years of age. True phimosis is the inability to pull back the foreskin because of fibrotic narrowing at the preputial orifice, not these physiologic adhesions.

SURGICAL CONDITIONS IN THE OLDER CHILD

Inguinal Hernia and Hydrocele

Inguinal hernias and hydroceles are extremely common in children. Their repair is the most common operation performed by pediatric surgeons. Hernias occur in 3% to 5% of children overall. The incidence rises to 30% in very premature infants. Conditions that may increase intra-abdominal pressure or weaken connective tissues (e.g., ascites, connective tissue disorders) may also predispose children to hernias. Boys are affected six times as often as girls. Inguinal hernias in children are virtually all indirect, with the hernia sac emerging through the internal inguinal ring. Direct and femoral hernias are rare.

Embryology

At 3 months' gestation, the processus vaginalis forms as an outpouching of the peritoneum and passes through the internal inguinal ring. This structure then migrates down the inguinal canal, out of the external ring, and into the scrotum, preceding the testicle, and comes to lie within the spermatic cord. The processus usually becomes obliterated around the time of birth, except for the most distal portion, which remains surrounding the testicle as the tunica vaginalis (Figure 23-15A).

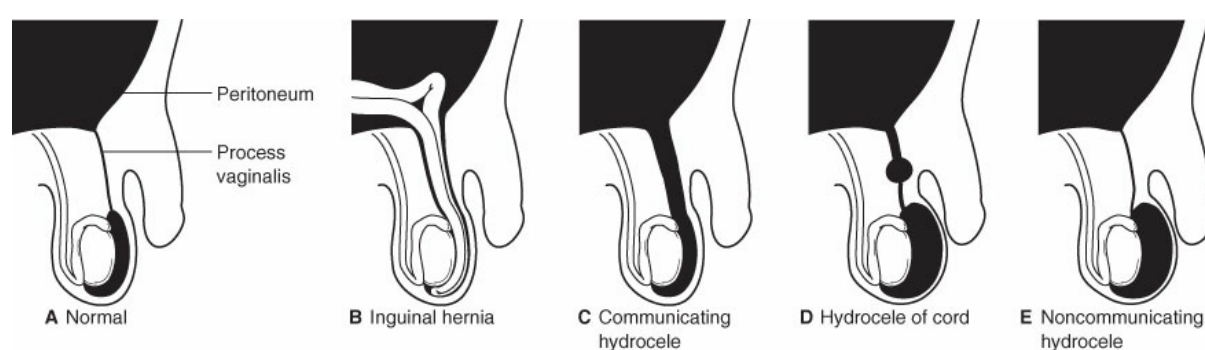

Figure 23-15 A, Normal anatomy. B, Inguinal hernia. C, Communicating hydrocele. D, Hydrocele of cord. E, Noncommunicating hydrocele. (From Lawrence PF. *Essentials of Surgical Specialties*. 3rd ed. Philadelphia, PA: Lippincott Williams & Wilkins; 2007.)

Pathophysiology

Continued patency of part or all of the processus vaginalis accounts for the development of hernias and

hydroceles. If the processus remains widely open proximally, in continuity with the peritoneal cavity, the intra-abdominal contents may variably protrude into it, forming an inguinal hernia (Figure 23-15B). If the processus remains open but is too narrow to admit any viscera, only peritoneal fluid may enter. Usually, this fluid surrounds the testicle within the widened tunica vaginalis, forming a communicating hydrocele (Figure 23-15C). Less often, if the distal processus is obliterated, the fluid accumulates above the testicle as a hydrocele of the spermatic cord (Figure 23-15D). Finally, with obliteration of the proximal processus, fluid may remain trapped distally in the tunica vaginalis, producing a noncommunicating hydrocele (Figure 23-15E).

In girls, the round ligament is a vestigial structure analogous to the spermatic cord and has the same relation to the processus vaginalis. In addition to bowel, the ovary or Fallopian tube may enter a patent processus. Of note, sliding hernias are more common in girls.

Clinical Presentation and Evaluation

Approximately half of all inguinal hernias appear during the first year of life. They occur twice as often on the right side as on the left because the right testicle descends later embryologically, and its processus is therefore less likely to have closed. Ten percent of inguinal hernias are bilateral. The hernia usually causes an intermittent bulge in the groin or scrotum, brought on by crying or straining. On examination, it is palpable as a firm mass that completely disappears with digital pressure (Figure 23-16). If not apparent, a hernia may be brought out by applying suprapubic pressure in infants or by asking older children to jump or strain. Suggestive evidence of an inguinal hernia consists of a palpable thickening of the spermatic cord where it crosses the pubic tubercle (i.e., “silk glove” sign). A hydrocele usually causes diffuse swelling of the hemiscrotum. If it communicates with the peritoneal cavity, it fluctuates in size throughout the day as it fills and empties. Noncommunicating hydroceles remain fairly constant in size but may gradually regress as fluid is absorbed.



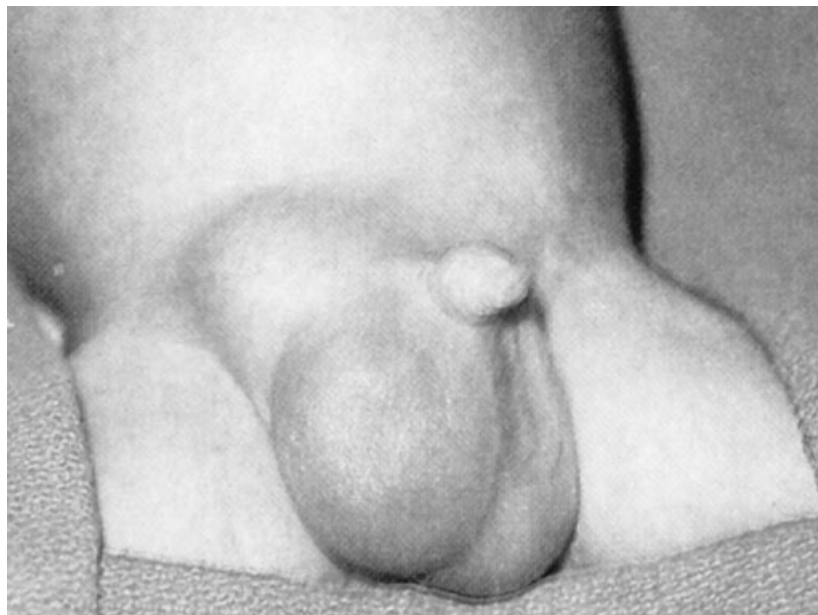

Figure 23-16 A right inguinal hernia in a 5-month-old boy. (From Lawrence PF. *Essentials of Surgical Specialties*. 3rd ed. Philadelphia, PA: Lippincott Williams & Wilkins; 2007.)

Hernias can almost always be differentiated from hydroceles on physical examination. A hydrocele is more mobile, is not reducible, and does not extend upward into the internal ring. A hydrocele of the cord may be more difficult to distinguish from an incarcerated hernia because both are manifested as an irreducible mass above the testis. Hydroceles, however, produce no symptoms, whereas incarcerated hernias are quite painful and may produce intestinal obstruction. Transillumination is not particularly reliable, especially in infants in whom the thin bowel wall may transmit light readily. Table 23-8 summarizes the differences between hernias and hydroceles.

TABLE 23-8 Differential Diagnosis of Groin Masses in Children

	Hydrocele	Reducible Inguinal Hernia	Incarcerated Inguinal Hernia
Age	Most <1 y	Any age	Any age
Overall state	Well	Well	Ill, anorexic, vomiting
Pain and tenderness	None	None	Severe
Diurnal changes	None or evening fluctuation	Protrudes on straining	Always protruded
Site of swelling	Usually scrotum	Groin with or without scrotum	Usually groin and scrotum
Physical findings	Round, smooth, mobile	Firm, elongated, disappears completely with pressure	Firm, fixed; cannot feel superior edge
Transillumination	++	None (except in infants)	±
Reducible	No	Yes	Possible
Abdominal x-ray	Normal	With or without air in groin	All in groin; bowel obstruction
Treatment	Repair at 1 y	Elective repair	Immediate attention

Treatment

Inguinal hernias in children never resolve and are at risk for incarceration and strangulation. The incarceration rate of inguinal hernia is approximately 10%, with highest incidence occurring in the first 6 months of life. Therefore, all inguinal hernias should be repaired by high ligation of the hernia sac at the internal ring. Repair of the floor of the inguinal canal, as is performed in adults, is unnecessary. The operation is usually carried out on an outpatient basis soon after diagnosis and can be performed via a small groin incision. Recently, some surgeons have adopted a laparoscopic approach. A dilemma is presented in the treatment of the very young and especially the premature infant because of the predisposition to postanesthesia apnea. If surgery is performed less than 52 weeks from conception, overnight monitoring in the hospital is necessary, including routine use of apnea monitor. Postoperative recovery is rapid in children, and complications (e.g., damage to the vas deferens or testicular vessels) and recurrence are uncommon.

An incarcerated hernia is an emergency, not only because of the risk of strangulation of the hernial contents, but also because the testicle may become ischemic. An incarcerated hernia in a child can almost always be reduced. Slow, persistent pressure is applied bimanually on the mass. The child is often sedated.

Infants must be monitored for apnea. Following successful reduction, hernia repair is delayed for 24 to 48 hours until edema of the sac subsides. If reduction fails, surgery is performed without delay.

A child with one inguinal hernia has an increased risk of having another one on the contralateral side. Although opinions vary, historically, surgeons recommend routine exploration of the opposite side in children with a greater likelihood of bilaterality, such as in premature boys, as well as in young girls. Currently, most surgeons simply observe the contralateral side or perform diagnostic laparoscopy by inserting a small-angled laparoscope into the peritoneal cavity through the hernia sac to visualize the opposite internal ring. Both internal rings are routinely examined in a primary umbilical laparoscopic approach.

Unlike hernias, most neonatal noncommunicating hydroceles resolve within the first or second year of life. Hydroceles that persist after that time or develop later are unlikely to resolve and should be electively repaired.

Umbilical Hernia

Pathophysiology

Umbilical hernias are caused by failure of the umbilical ring to contract completely. They are especially common in African American infants or children, in whom the incidence approaches 50%. Unlike inguinal hernias, most umbilical hernias resolve spontaneously during childhood. The risk of incarceration in infants is extremely low.

Clinical Presentation and Evaluation

The diagnosis is apparent by the presence of a bulge within the umbilicus. The fascial defect is readily palpable after the mass is reduced. Diastasis recti, which does not require operative intervention, may occasionally be confused with an abdominal wall hernia.

Treatment

Surgery is usually recommended when the hernia persists beyond 4 years of age. Parents are often anxious about these very visible protrusions. If the fascial defect remains larger than 1.5 cm by the time the child is 2 years old, spontaneous closure is unlikely and early repair may be considered. Girls especially should have an umbilical hernia corrected before pregnancy, a time when increased intra-abdominal pressure could lead to complications. Skin excoriation over the hernia and pain from incarcerated fat are other rare indications for early operation. Occasionally, a proboscis skin deformity will necessitate umbilicoplasty at the time of primary fascial repair.

Cryptorchidism

A cryptorchid testis is one that has not descended into the scrotum, an event that normally takes place between the seventh and ninth months of gestation. The incidence of cryptorchidism at the time of birth is 3% in term infants and up to 30% in preterm infants. Most testes that are cryptorchid at birth spontaneously descend within the first year.

Pathophysiology

Ultrastructural studies show that by the second year of a child's life, undescended testes already have histologic abnormalities. The fertility potential of an undescended testis is never 100%, but its repositioning in the cooler

scrotal environment maximizes the potential for sperm production and function. Evidence suggests that if a testis is left undescended, it may adversely affect spermatogenesis in the opposite, normally descended testicle.

The incidence of subsequent testicular malignancy in children with undescended testes is 10 to 40 times that of the general population. This risk begins to increase in young adulthood. Recent evidence, based on longitudinal studies of adults who had orchidopexy performed as young children, suggests that successful orchidopexy in young childhood reduces the risk of subsequent testicular cancer to that of normal controls. Orchidopexy performed in older children and adolescents does not reduce the risk of testicular malignancy, but it facilitates the early detection of testicular tumors on physical examination. Other problems encountered in boys with cryptorchidism include an increased risk of testicular torsion, more vulnerability to trauma, and psychological concerns.

Almost all undescended testes are associated with a patent processus vaginalis. This predisposition to the development of indirect inguinal hernias is corrected at the time of orchidopexy.

Clinical Presentation and Evaluation

A cryptorchid testicle is absent from the scrotum and may be palpable in the groin. It must be differentiated from the much more common retractile testis that is pulled up transiently by an active cremasteric reflex. If the testicle can be manipulated into the scrotum without tension, even if it does not remain there, the parents can be assured that no abnormality is present and that observation alone is indicated. A cryptorchid testis may also be present ectopically. Therefore, examination should include careful palpation of the suprapubic, perineal, and upper inner thigh areas.

A testicle that is not palpable may be absent or located above the internal ring. Although ultrasound, CT, and MRI scanning have been advocated as imaging modalities, failure to visualize a testicle is not sufficient proof of its absence. Laparoscopy has become the procedure of choice because in many instances it allows both accurate diagnosis and treatment (Figure 23-17). In infants with bilateral nonpalpable testes, a human chorionic gonadotropin (hCG) stimulation test may be performed. If the serum testosterone level does not rise markedly in response to hCG administration, no testicular tissue exists.

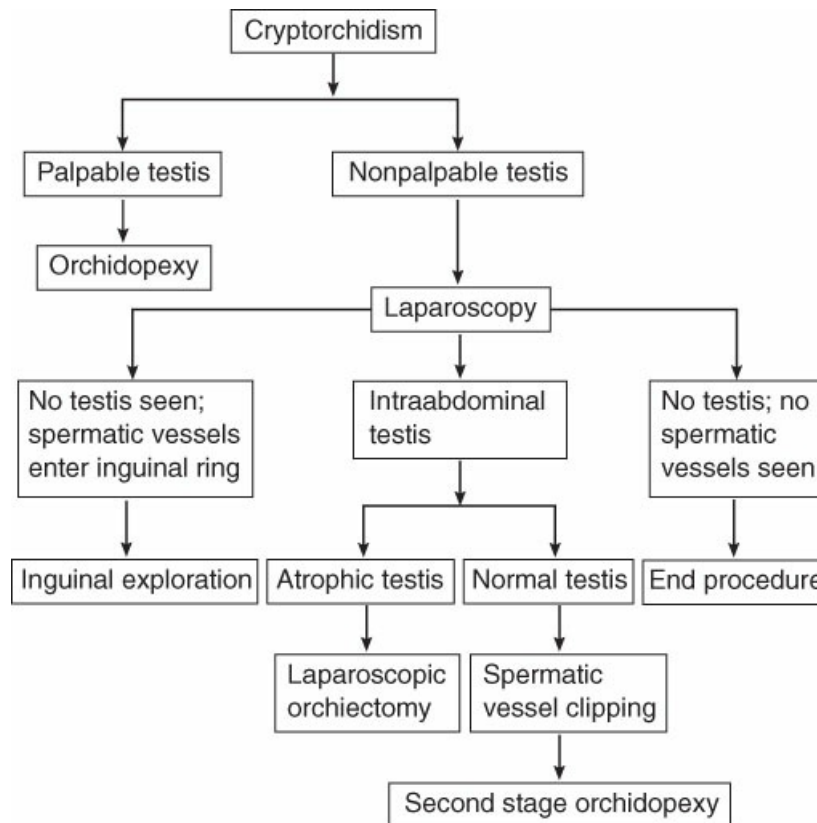

Figure 23-17 Algorithm for the management of a cryptorchid testis. (From Lawrence PF. *Essentials of Surgical Specialties*. 3rd ed. Philadelphia, PA: Lippincott Williams & Wilkins; 2007.)

Treatment

Hormonal treatment with hCG and, more recently, luteinizing hormone-releasing hormone has been advocated as an initial treatment of cryptorchidism. However, the results are conflicting. Hormonal therapy may rationally be attempted in boys with bilateral cryptorchidism, in whom it is more plausible that an underlying hormonal deficiency is responsible for the undescended testes.

Orchidopexy is recommended for all boys whose testes remain undescended. It is usually performed between 6 and 12 months of life. After appropriate dissection and closure of the patent processus vaginalis, the testicle is secured to a dartos pouch in the lower hemiscrotum (Figure 23-18). Orchiectomy, either laparoscopic or open, is indicated for atrophic testes and those first encountered in late puberty. Testicular prosthesis can be considered.

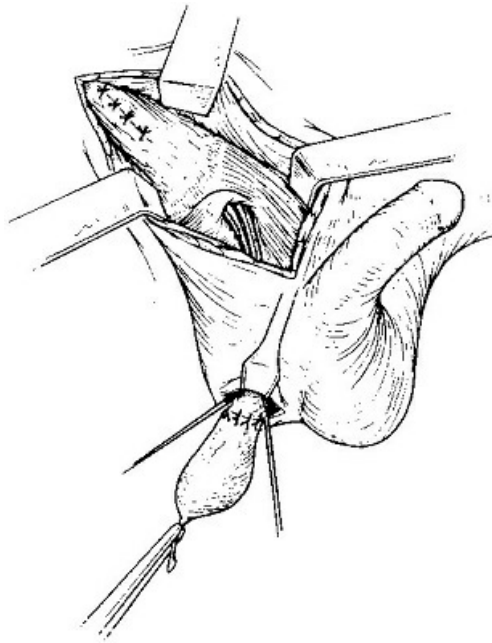

Figure 23-18 Orchiopexy for cryptorchidism. The undescended testicle is brought down and implanted into the scrotum between the dartos layer and the skin. (From Lawrence PF. *Essentials of Surgical Specialties*. 3rd ed. Philadelphia, PA: Lippincott Williams & Wilkins; 2007.)

Prognosis

After early successful orchidopexy for unilateral cryptorchidism, 80% to 90% of boys are subsequently fertile. Only 50% of boys with bilateral cryptorchidism are fertile after bilateral orchidopexy. In contrast, testosterone production by the testes is unaffected by their location, and secondary sexual characteristics develop normally in all of these boys. Young men whose orchidopexy was performed in older childhood should be advised to do regular testicular self-examinations.

Pyloric Stenosis

Pyloric stenosis is a progressive hypertrophy of the musculature of the pylorus in infancy, leading to gastric outlet obstruction. It is a common disorder, occurring in 1:500 infants. It affects males four times as often as females, and it has a strong familial component.

Pathophysiology

The etiology of pyloric stenosis is not known. One hypothesis suggests abnormal development of the ganglion cells in the wall of the pylorus. Another proposal is that milk curds propelled against the pylorus produce submucosal edema that initially blocks the gastric outlet, leading to subsequent work hypertrophy of the muscular pylorus.

Clinical Presentation and Evaluation

An infant with pyloric stenosis typically presents at 2 to 8 weeks of age with nonbilious vomiting after feeds. The vomiting, which may be projectile, becomes progressively worse until little is kept down. The infant remains hungry between vomiting episodes and sucks vigorously. Stool frequency and urinary output may

diminish.

On examination, the infant may appear irritable and dehydrated to a variable degree. Peristaltic waves are sometimes seen moving across the abdomen. The hallmark of pyloric stenosis is the palpable “olive,” a hard, round, movable mass in the epigastrium. Success in palpating the pyloric mass depends on the examiner’s experience and patience. The infant can be given an electrolyte and mineral supplement (Pedialyte) or a pacifier coated with sugar to promote relaxation. Then the stomach can be emptied with a nasogastric tube. When an olive is identified, no imaging studies are necessary.

If no palpable olive is found, ultrasonography is highly accurate in diagnosing pyloric stenosis because the length, diameter, and wall thickness of the pylorus are all increased (Figure 23-19). If this study is equivocal, a upper GI (UGI) is obtained. It shows a narrowed, elongated pyloric channel with shouldering.

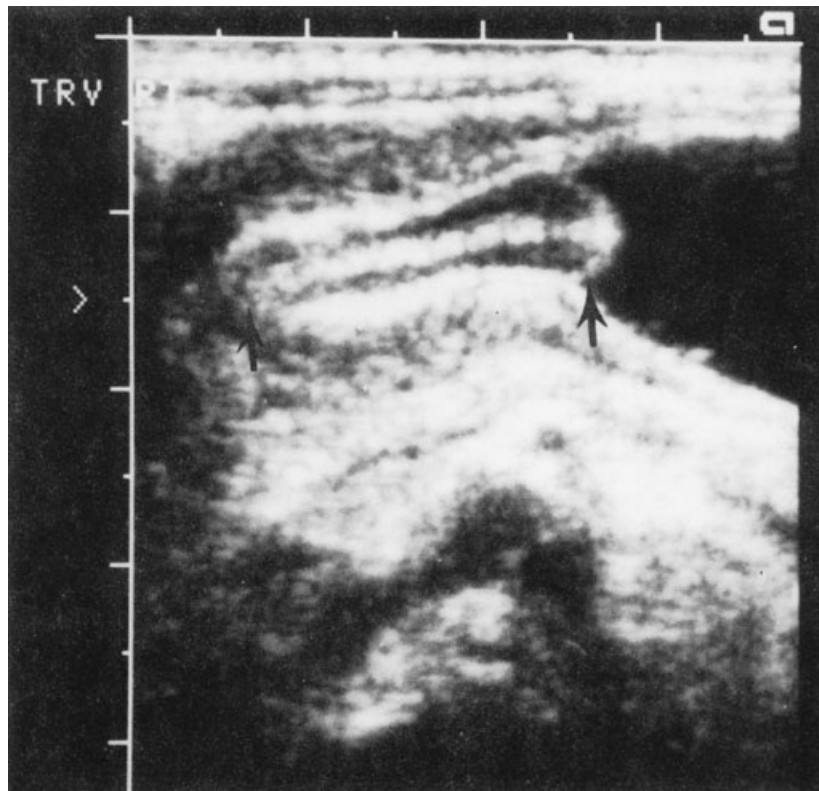

Figure 23-19 Ultrasound appearance of pyloric stenosis. The narrowed, elongated pyloric channel (*between arrows*) has thickened walls. (Reprinted from Lesions of the stomach. In Ashcraft K, ed. *Atlas of Pediatric Surgery*. Philadelphia, PA: WB Saunders; 1994:292. Copyright © 1994 Elsevier. With permission.)

Treatment

Appropriate preoperative rehydration is essential. These infants have been vomiting gastric contents and often have hypochloremic, hypokalemic, metabolic alkalosis. Depending on the extent of dehydration and alkalosis, D5% in $\frac{1}{2}$ normal saline or D5% in normal saline with 20 to 40 mEq/L KCl is administered at $1\frac{1}{2}$ to 2 times the maintenance rate. When urine output is 1 to 2 mL/kg/hour and serum electrolytes are normal, operative correction may proceed with a pyloromyotomy, either open or laparoscopically. This procedure involves a longitudinal split of the hypertrophic pyloric muscle that extends down to the mucosa but does not enter it (Figure 23-20). Feeding is initiated 2 to 4 hours postoperatively and increased gradually until a regular

schedule is tolerated.

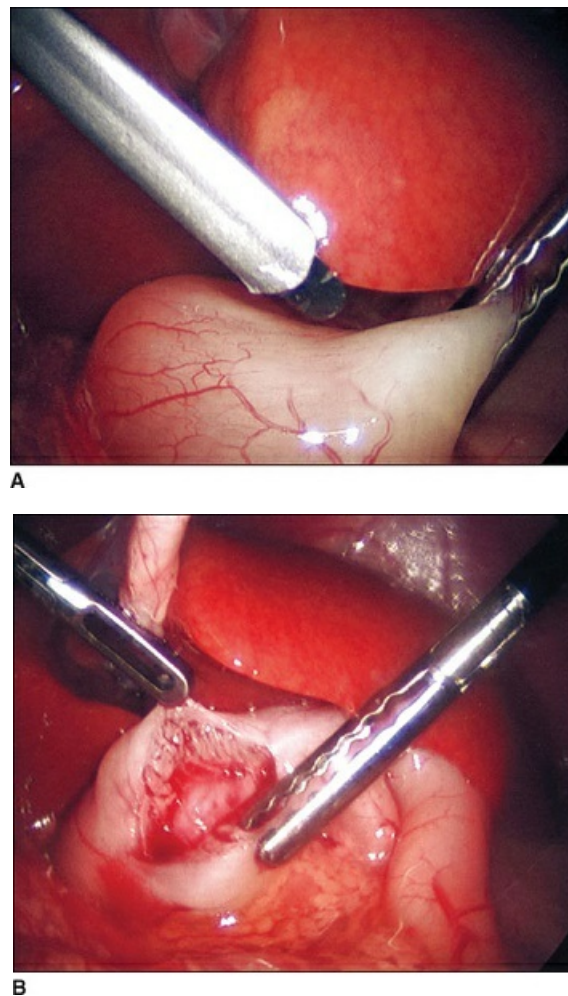

Figure 23-20 Laparoscopic pyloromyotomy. A, The hypertrophic pylorus is secured. B, Longitudinal incision that extends down to, but not through, the mucosa.

Prognosis

Infants may have transient vomiting postoperatively, either as a result of a chronically overdistended stomach or from mucosal irritation. Significant complications are rare.

Acute Abdomen

Children who have acute abdominal pain present a challenge for all physicians involved in their care. The diagnostic dilemma involves differentiating children who need immediate surgery from the many others who may be managed conservatively. Several factors contribute to the diagnostic challenge:

1. Young children tend to have a uniform response to infection. Whether they have streptococcal pharyngitis, pneumonia, viral gastroenteritis, or appendicitis, they often have fever, vomiting, and a stomach ache.
2. Most surgical diseases in children are age-dependent. The relative risks for various conditions vary significantly with age.

3. Children have a limited ability to express their symptoms. The younger they are, the less likely they are to have classic manifestations of various abdominal conditions.
4. A child who is in pain is not a cooperative patient, and even a simple abdominal examination can be a challenge. A child who is asleep or lying in his or her parent's arms should be first examined in that position. Waking the child or placing him or her in the supine position causes crying and voluntary guarding and significantly reduces the effectiveness of the examination. Building trust through patient interaction with the child and very gentle initial palpation is crucial.
5. Parental anxiety adds to the stress of the situation.

Despite these factors, in most cases, a diagnostic decision can be made chiefly on the basis of a thorough clinical assessment and a few simple added investigations. Although a pathologic diagnosis must be sought, the key decision in acute abdominal pain is whether the child warrants observation or requires immediate surgery. The index of suspicion must be high. In cases of uncertainty, overnight observation with serial examinations by the same observer is warranted.

Appendicitis

Acute appendicitis is the most common condition that requires emergency surgery in childhood. It is rare in infancy, but after that, its incidence increases progressively, peaking in adolescents and young adults. Appendicitis is caused by obstruction at the base of the appendiceal lumen by a fecalith or lymphoid hyperplasia. Mucosal secretions distend the appendix and increase intraluminal pressure, leading to bacterial overgrowth and impairment of perfusion. Without prompt treatment, perforation occurs in 24 to 48 hours. Delayed presentation is much more likely in young children and thus perforation rates are higher.

Clinical Presentation and Evaluation

The initial symptom is almost always pain, although the classic migratory progression from the periumbilical area to the right lower quadrant may not be elicited. Anorexia, nausea, and vomiting are common. The temperature is typically mildly elevated. An early, high fever suggests another diagnosis. Later, it may signify a ruptured appendix. The cheeks are often flushed, and the child is unusually quiet, lying with the knees pulled up. Abdominal examination usually shows diminished bowel sounds and signs of localized peritonitis, with involuntary guarding, tenderness, and rebound in the right lower quadrant. Children with a ruptured appendix are often septic, have abdominal distention from an ileus, and have frank peritonitis. They may also have a right lower quadrant or rectal mass.

Laboratory studies should include a CBC and urinalysis. The white blood cell count is usually elevated or shifted to the left. β -hCG levels should always be obtained in adolescent girls to exclude ectopic pregnancy. Abdominal x-ray films are obtained only in patients in whom the diagnosis of appendicitis is questionable and in the very young, in whom the diagnosis is always difficult. The only pathognomic sign of appendicitis is a calcified fecalith that can be visualized in 5% to 15% of cases (Figure 23-21). Ruptured appendicitis in children may lead to an incomplete small bowel obstruction. CT scans are reported to be 95% accurate in identifying an acutely inflamed appendix but are associated with significant exposure to ionizing radiation. Of increasingly recognized importance, data suggest that 1 in 1,000 children who receive an abdominal CT scan

will develop a life-threatening malignancy later in life. In children in whom there is doubt about the diagnosis of appendicitis, ultrasonography is preferred, and in expert hands it is more than 90% accurate.



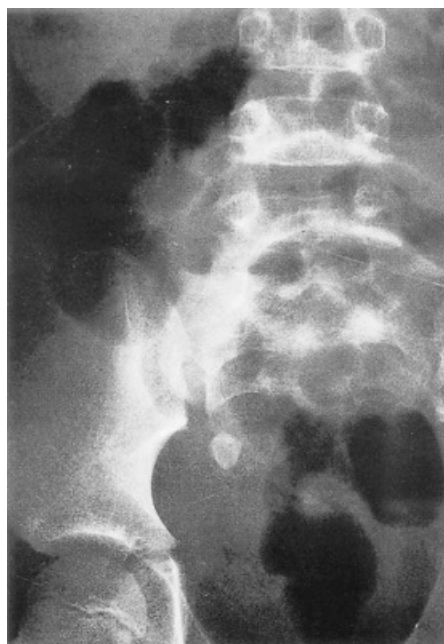

Figure 23-21 Calcified fecalith. (Reprinted from Liebert PS, ed. *Color Atlas of Pediatric Surgery*. 2nd ed. Philadelphia, PA: WB Saunders; 1996:188. Copyright © 1996 Elsevier. With permission.)

Treatment

The standard treatment for acute appendicitis is appendectomy performed after IV hydration and the administration of broad-spectrum antibiotics. Timing of appendectomy has evolved from a true surgical emergency to a more accepted practice of performing the procedure within 8 hours of arrival. This case can be done laparoscopically, but the advantages in children are less pronounced compared with the adult population. Single-incision laparoscopic surgery is a technique gaining increasing popularity for the treatment of appendicitis. If the appendix is not ruptured, postoperative antibiotics are unnecessary. For perforated appendicitis, antibiotics are usually given for a minimum of 3 days postoperatively and discontinued when the patient has been afebrile for 48 hours and has a normal white blood cell count. Recovery from nonruptured appendicitis is rapid, and children are usually discharged within 24 to 48 hours. Children who present with perforated appendicitis and an established intra-abdominal abscess are referred to interventional radiology for percutaneous image-guided drain. When the appendix has not been removed, an “interval” appendectomy is performed electively in 6 to 8 weeks, although recent evidence questions whether this operation is necessary.

Common Complications

Perforated appendicitis has a significant incidence of complications, particularly intra-abdominal abscesses and wound infections. Abscesses are often drained percutaneously or transrectally under ultrasound guidance. Wound infections are opened and drained. Trocar complications including bladder and bowel injury are rare.

Intussusception

Intussusception is a telescoping of one portion of the intestine into another. It is usually ileocolic, and the distal ileum invaginates and advances for a variable distance into the colon. Intussusception is an emergency condition, because the involved intestine can become strangulated.

Pathophysiology

Intussusception typically affects children between 6 and 18 months of age. Viral hypertrophy of Peyer's patches in the intestinal submucosa accounts for most cases. Less often, a pathologic lead point is found (e.g., Meckel's diverticulum, polyp, lymphoma, hematoma). These conditions are more prevalent in children who have intussusception at a later age.

Clinical Presentation and Evaluation

Intussusception often follows a viral illness and is seasonal. It is characterized by intermittent bouts of colicky abdominal pain during which the child cries and draws the knees to the chest. Between episodes, the child is initially well but becomes increasingly lethargic. Vomiting is common and eventually becomes bilious as intestinal obstruction develops. Blood and mucus may be passed rectally as "currant jelly" stools as a result of congestion and ischemia of the intestinal mucosa.

On examination, these children may be irritable or somnolent, as well as dehydrated. A tender, sausage-shaped mass can sometimes be palpated in the right upper abdomen. Digital rectal examination may yield blood and mucus. Abdominal x-rays may appear normal or show a paucity of air in the right lower quadrant. Eventually, dilated small intestinal loops consistent with obstruction develop.

Unfortunately, the diagnosis can be difficult because intermittent crying spells are very nonspecific in children and many more suggestive findings may be absent. If intussusception is suspected, the standard investigation is barium or air-contrast enema. Ileocolic intussusception appears as a filling defect in the colon, at which point the flow of contrast material stops (Figure 23-22). Ultrasound can also be diagnostic by showing the intussuscepted mass in the right flank, with obstructed flow across the ileocecal valve.

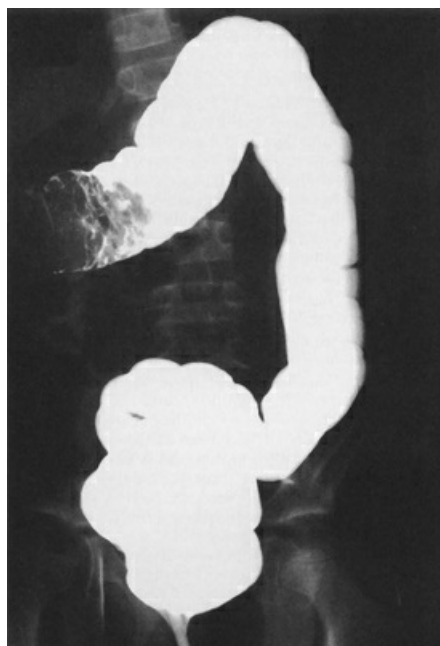

Figure 23-22 Ileocolic intussusception. Barium enema outlines a filling defect in the transverse colon. (From

Lawrence PF. *Essentials of Surgical Specialties*. 3rd ed. Philadelphia, PA: Lippincott Williams & Wilkins; 2007.)

Treatment

The pressure of contrast or air (favored) during administration of the enema is used to reduce the intussusception and is successful in over 90% of cases. Repeat enema, several hours following the initial attempt, is appropriate for a partially reduced intussusception. After successful reduction, the child is admitted overnight for observation. Surgery must be performed promptly if nonoperative reduction fails. After expeditious hydration and antibiotics, the intussusception is manually reduced, either laparoscopically or via an open procedure, and the surgeon investigates for a lead point.

Prognosis

Recurrent intussusception occurs in 5% to 8% of children, regardless of the method of reduction.

Meckel's Diverticulum

A Meckel's diverticulum occurs in 2% of the population. It is located in the ileum, within 2 feet (100 cm) of the ileocecal valve.

Pathophysiology

A Meckel's diverticulum contains heterotopic tissue in 50% of symptomatic patients. It is most often lined with gastric mucosa. Embryologically, the yolk sac communicates with the intestine through the vitelline (omphalomesenteric) duct. If this structure does not involute and remains completely open, intestinal contents drain from the umbilicus after cord separation, and a vitelline fistula forms. Much more commonly, only the intestinal side of the vitelline duct remains patent and creates a Meckel's diverticulum. The distal end may lie freely or may be attached to the undersurface of the umbilicus by a fibrous band.

Clinical Presentation and Evaluation

Although most Meckel's diverticula are clinically silent, they may be complicated by bleeding, obstruction, and inflammation. Bleeding results from peptic ulceration adjacent to the ectopic gastric mucosa of the diverticulum. It usually occurs in children younger than 5 years of age. The bleeding is typically dark red and painless, and it may be massive. Contrast x-rays rarely visualize the diverticulum. Technetium-99m pertechnetate isotope scan is preferred because the isotope is taken up by the ectopic gastric mucosa.

A Meckel's diverticulum can cause intestinal obstruction by acting as the lead point of an intussusception or by allowing the intestine to twist around it as a volvulus when the diverticulum is fixed to the anterior abdominal wall.

Meckel's diverticulitis occurs in somewhat older children and is almost always misdiagnosed preoperatively because its manifestations are so similar to those of appendicitis. Whenever a normal appendix is found at laparotomy for presumptive appendicitis, the distal ileum must be inspected for the possibility of Meckel's diverticulitis.

Treatment

A symptomatic Meckel's diverticulum is resected by laparotomy or laparoscopic surgery. Asymptomatic

diverticula found incidentally at surgery are usually resected if the child is young, if the diverticulum has a narrow neck, if it is attached to the abdominal wall, or if heterotopic tissue is palpable within its lumen.

Gastrointestinal Bleeding

GI bleeding may be frightening to parents, but it is usually mild and readily managed. The most likely sources of bleeding in a child may be suspected by the patient's age, the level of the bleeding (upper or lower), the color and amount of blood, and the associated findings. If the bleeding is massive and the child is hemodynamically unstable, rapid resuscitation is required, with insertion of large-bore IV catheters, fluid administration and blood transfusions, and prompt investigation of the cause. For smaller amounts of bleeding, which is much more common, outpatient evaluation is appropriate. Common causes include anal fissure, gastroenteritis, polyps, and inflammatory bowel disease.

Gastroesophageal Reflux

The reflux of stomach contents into the esophagus is known as GER. GER is particularly common in infants and children who have neurologic impairments. Although most children with GER are managed successfully with medical measures alone, surgical procedures to combat reflux are now among the most common major operations performed in children.

Pathophysiology

GER is common in normal babies because the lower esophageal sphincter is relatively incompetent for the first few months of life. This type of GER is usually self-limited because its incidence and severity decrease with normal growth and development. Patients with neurologic disorders may have motor and reflex abnormalities of the entire foregut, including disordered swallowing, reduced esophageal clearance, an incompetent lower esophageal sphincter, and delayed gastric emptying. All of these conditions predispose patients to GER and its complications at all ages.

Clinical Presentation and Evaluation

In most infants, GER is of minor consequence. It is responsible for the occasional regurgitations and "wet burps" seen. In some cases, vomiting is more severe and may even mimic pyloric stenosis. Clinically significant complications of GER include (1) failure to thrive (inadequate growth and weight gain because of chronic regurgitation); (2) aspiration of gastric contents into the lungs, causing recurrent pneumonia or reactive airway disease; (3) apnea, probably because of reflux-induced laryngospasm or a vagal reflex (may be one cause of sudden infant death syndrome); and (4) peptic esophagitis, which can lead to GI bleeding, stricture formation, and Barrett's esophagus (more common in older children). Patients who have certain underlying disorders, including chronic neurologic impairment, EA, and diaphragmatic hernias, are more likely to have severe GER.

Evaluation of a child with significant GER is initiated with a barium swallow to rule out obstructive lesions and to define the anatomy. If massive GER is observed, no further diagnostic studies may be necessary. If GER is suspected clinically but not documented radiographically, more sensitive tests (e.g., pH probe study, nuclear scintiscan of the esophagus) are indicated. Endoscopy is useful to demonstrate

esophagitis and its complications, but it is used much less often in children than in adults. Manometry is rarely useful in children.

Treatment

GER is so common in babies that the diagnosis and initial treatment are often based on the clinical impression alone. Medical management, including upright positioning, thickening of feeds, and agents to promote gastric emptying (e.g., metoclopramide), is usually effective for uncomplicated reflux. H₂ blockers or proton pump inhibitors are used to prevent or treat esophagitis.

Surgery is indicated if medical management does not control the complications of GER, or sooner for life-threatening complications (e.g., apnea or aspiration pneumonia). Surgery is more likely to be necessary if the child has an underlying condition that predisposes to GER. Many operative procedures have been devised, but the Nissen fundoplication, in which the gastric fundus is wrapped 360° around the lower esophagus, is most commonly performed and may be done laparoscopically. If long-term access for enteral feeding is anticipated, a gastrostomy tube is placed at the time of the procedure.

Common Complications

Possible complications of antireflux procedures include inability to vomit and the gas-bloat syndrome, in which patients become distended after feeding because they cannot burp. Children usually outgrow these problems. Recurrence of GER after antireflux surgery is much more common in neurologically impaired children than in the general population.

Chest Wall Deformities

A variety of skeletal malformations of the chest wall may present at birth or in early childhood. The most common of these are pectus excavatum, pectus carinatum, and mixed defects.

Pathophysiology

Pectus excavatum, or “funnel chest,” is characterized by a depression of the sternum and sharp angulation of the lower costal cartilages where they bow out over the upper abdomen (Figure 23-23). It occurs in up to 1 in 400 births and has a strong familial component. Several theories exist to explain the pathogenesis of pectus excavatum, but none has been proven. The involved costal cartilages are abnormal, on both gross and microscopic inspection. Pectus carinatum, or “pigeon breast,” is characterized by protrusion of the anterior chest wall. It is believed to be caused by an overgrowth of the costal cartilages and is much less common than pectus excavatum.

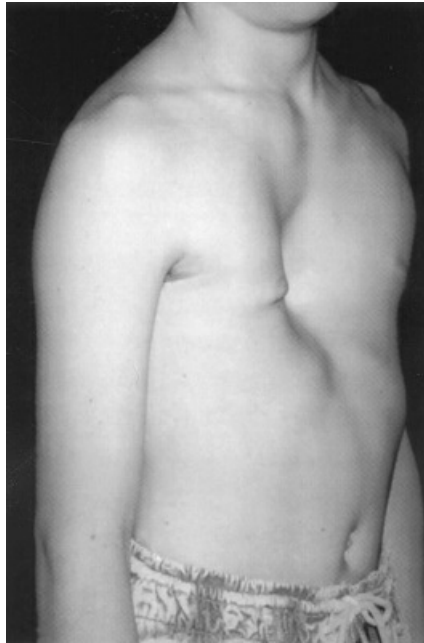

Figure 23-23 A 15-year-old boy with pectus excavatum. (From Lawrence PF. *Essentials of Surgical Specialties*. 3rd ed. Philadelphia, PA: Lippincott Williams & Wilkins; 2007.)

Clinical Presentation and Evaluation

Young children with chest wall deformities are usually brought for evaluation by parents who are concerned about the obvious cosmetic problem. Boys may be unwilling to expose their chests while swimming or engaging in sports. Symptoms caused by restrictive pulmonary changes are more common in older children and adolescents, and include easy fatigability, reduced stamina and endurance, and an increased incidence of respiratory illness. In severe forms of pectus excavatum, the heart is displaced into the left side of the chest, and inspiratory expansion of the lungs is inhibited. Thoracic CT scans provide information regarding displacement of the heart and assessment of lung volumes. Additionally, the Haller index, representing a ratio of the greatest transverse diameter of the chest compared with the maximal depression of the sternum, is calculated. Pulmonary function tests can be used to determine the physiologic abnormalities when symptoms are present. Most children with pectus carinatum do not have cardiopulmonary impairment, and consideration for operative correction is based on the severity of the deformity.

Treatment

The traditional operation for pectus excavatum involves resection of the involved costal cartilages for the entire length of the deformity and elevation of the sternum to a neutral position via a wedge osteotomy anteriorly. The sternum is then stabilized in this position using a supporting substernal stainless steel bar that is removed within a year as healing in the new position is complete. A similar procedure is performed for pectus carinatum. Of note, custom bracing is a viable nonoperative option for pectus carinatum, especially in young patients. A newer procedure for pectus excavatum, the so-called *Nuss procedure*, involves the insertion of a semicircular bar under the sternum and anterior ribs via small incisions on either side of the chest under thoracoscopic vision. The bar is left in place for 2 years, when permanent remolding of the sternum and costal cartilages has occurred.

Common Complications

Early postoperative complications of the traditional procedure for pectus excavatum and carinatum include pneumothorax; fluid accumulation in the pleural cavity, mediastinum, or subcutaneous space; and wound infection, dehiscence, and hematoma. Later complications include migration of the stabilizing bar and a 5% to 10% rate of recurrence after the bar is removed. Impaired chest wall growth has been noted in adolescents whose corrective surgery was done during young childhood. This has been attributed to intraoperative injury to the costochondral junctions, which are the longitudinal growth centers for the ribs. Identification of this late complication has prompted many surgeons who perform the traditional procedure for chest wall deformities to delay surgery until after the pubertal growth spurt or to perform the Nuss procedure. Complications of the Nuss procedure are similar to those of the traditional procedure and also include injury to thoracic organs during insertion of the bar.

Neck Masses

Neck masses are often found in children and seldom carry the same ominous import as they do in adults, although certain malignancies do occur. In most cases, neck masses are accurately diagnosed by history and physical examination alone. Surgical excision may be required for definitive treatment and occasionally for diagnosis. Neck masses are classified according to their location. Table 23-9 lists the most common types of neck masses in children.

TABLE 23-9 Neck Masses in Children

Location	Type
Midline	Thyroglossal duct cyst
	Ectopic thyroid
	Thyroid masses
	Dermoid and epidermoid cysts
	Lymphadenopathy
Lateral	Lymphadenopathy
	Cystic hygroma
	Branchial cleft cysts
	Torticollis

Midline Neck Masses

Among the midline neck masses found in the older child are thyroglossal duct cysts, ectopic thyroid, dermoid or epidermoid cysts, enlarged lymph nodes, and thyroid masses. Some surgeons recommend thyroid scan prior to the excision of thyroglossal ducts; however, others argue that the tissue is dysgenetic and should be removed regardless.

Embryologically, the thyroid gland descends from the base of the tongue. If the thyroglossal duct, along the path of descent, does not obliterate, a thyroglossal duct cyst can result. This cyst usually appears between 2

and 10 years of age as a firm, round, midline neck mass (Figure 23-24). It rises with swallowing and protrusion of the tongue. Infection often occurs. A thyroglossal duct cyst must be removed with its tract and the center of the hyoid bone, or recurrence can be expected.

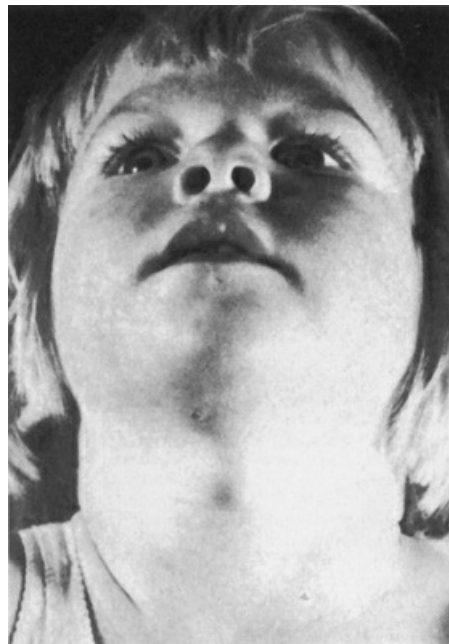

Figure 23-24 A thyroglossal duct cyst in a 5-year-old girl. (From Lawrence PF. *Essentials of Surgical Specialties*. 3rd ed. Philadelphia, PA: Lippincott Williams & Wilkins; 2007.)

In an ectopic thyroid, the gland is arrested in its antenatal descent. It may present as a midline neck mass and is the patient's only thyroid tissue. An ectopic thyroid gland may be divided and moved bilaterally, or excised. The patient then receives thyroid replacement therapy.

A dermoid or epidermoid cyst arises from trapped epithelial elements and may present as a midline neck mass. It is usually more superficial than a thyroglossal duct cyst. Enlarged lymph nodes (lymphadenopathy) may also appear in the midline of the neck.

Thyroid masses are usually recognized by their location. Although uncommon in children, they may be caused by the same abnormalities as in adults. A thyroid nodule in a child is more likely to be malignant. Either lobectomy with biopsy or needle aspiration biopsy and an attempt at suppression with thyroid hormone (if the patient does not have hyperthyroidism) is recommended.

Lateral Neck Masses

Lateral neck masses in older children may involve the lymph glands, lymphatic vessels, branchial cleft cysts and sinuses, or the sternomastoid muscle.

Acute cervical lymphadenitis occurs predominantly in young children as a result of staphylococcal or streptococcal infection, usually after an upper respiratory infection. The child is febrile, and the swelling shows signs of inflammation, including erythema and tenderness. Antibiotics may be curative, but if the mass becomes fluctuant, incision and drainage are necessary.

Chronic lymphadenopathy is extremely common in the cervical region. It usually represents nonspecific benign hyperplasia. Other causes of chronically enlarged cervical lymph nodes are infections with

mycobacteria (usually nontuberculous), cat scratch disease, and, rarely, lymphoma. Lymphoma is more likely if the nodes are hard or fixed, if the nodes continue to grow, and if the patient has systemic symptoms of fever, malaise, and weight loss. An open biopsy of enlarged cervical lymph nodes is indicated if they are larger than 2 cm and persist for 6 weeks, or sooner if malignancy is suspected on the basis of physical findings.

Cystic hygromas, or lymphangiomas, are congenital malformations of the lymphatic vessels characterized by multiloculated cysts filled with lymph. They may occur anywhere but are most common in the posterior triangle of the neck, followed by the axilla. Many are present at birth and almost always appear by 2 years of age. A multimodal approach including a liberal use of sclerosing agents such as doxycycline and/or surgical excision offer the best opportunity for permanent cure. Infants with large airway compromising hygromas may require ex utero intrapartum treatment procedures for safe delivery.

Branchial cleft cysts and sinuses arise when the various branchial clefts and arches do not completely resorb. Sinuses usually present in early childhood as small cutaneous openings that drain clear fluid. Cysts are noted as subcutaneous masses in older children, because fluid gradually accumulates within them. They are less complete abnormalities than sinuses, in that external closure has occurred. Skin tags and collections of cartilage may also occur. Remnants of the second branchial cleft are the most common and are located along the anterior border of the sternomastoid muscle. Remnants of the first cleft are found near the ear or the angle of the mandible. These cysts and sinuses may become infected, and resection is indicated as soon as infection is controlled.

Neonatal torticollis, or wry neck, is caused by fibrosis and shortening of the sternomastoid muscle. A traumatic cause is hypothesized, with hematoma formation and organization within the muscle. The infant has a firm neck mass. The face is rotated away from the affected side, and the head is tilted toward the ipsilateral shoulder. Ultrasound confirms that the mass is within the muscle. Passive rotational exercises by the parents are usually curative. Surgical division of the sternomastoid muscle is reserved for rare treatment failures. Untreated, torticollis may lead to permanent facial asymmetry.

Vascular Tumors

Vascular tumors are common in childhood and are found in 10% of children during the first year. The terminology used to describe them is variable and confusing. Biologic classification is the most useful. Hemangiomas are biologically active benign vascular tumors characterized initially by cellular proliferation and followed in most cases by involution. In contrast, vascular malformations are biologically inert errors of morphogenesis of vessels. They are not proliferative and grow only with the child.

Hemangiomas

Most hemangiomas appear within the first few weeks after birth as a small red spot that grows rapidly during the first year and then slowly regresses over the next several years. They are commonly located on the head and neck but may be found anywhere. Hemangiomas may be superficial or deep and may involve the viscera. Superficial lesions, or capillary hemangiomas, are firm, bright red, and raised. They are the most likely to regress (Figure 23-25). Deep or cavernous lesions are softer and may have a blue discoloration. They may be less likely to resolve.

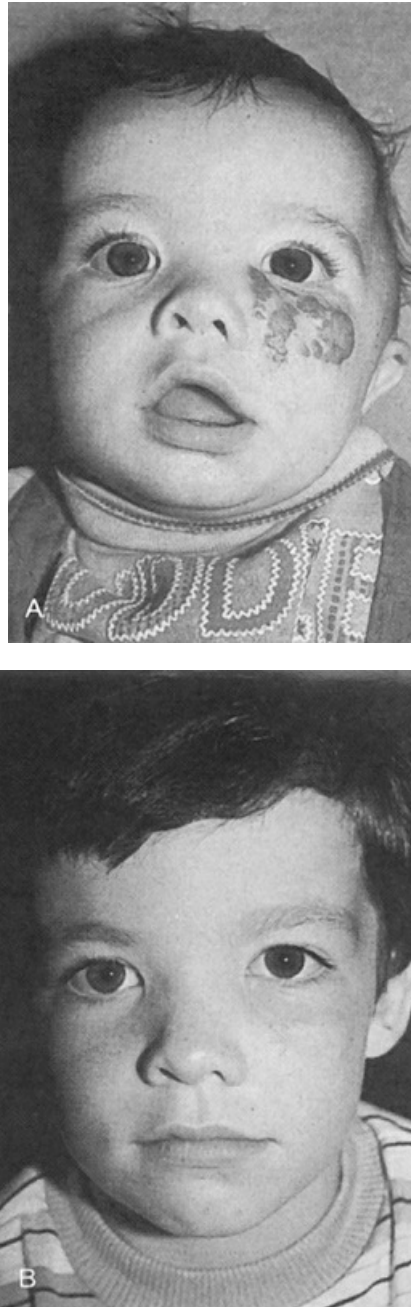

Figure 23-25 A, A superficial hemangioma in an infant boy. B, Regression by 5 years of age. (From Lawrence PF. *Essentials of Surgical Specialties*. 3rd ed. Philadelphia, PA: Lippincott Williams & Wilkins; 2007.)

Most hemangiomas should be left alone because the overwhelming majority resolve spontaneously in early childhood. Indications for treatment include significant facial distortion, interference with function (e.g., as occurs with lesions of the eyelid or airway), thrombocytopenia from platelet trapping, and congestive heart failure. Management includes steroids (by intralesional injection or systemically), cyclophosphamide, α -interferon, embolization, and surgical excision, depending on the location and characteristics of the hemangioma.

Vascular Malformations

Vascular malformations are much less common than hemangiomas and tend to remain stable over time. One

such malformation, the port wine stain, is seen at birth as a red or purple nonraised lesion, usually on the face. Another vascular malformation is a congenital arteriovenous fistula. These anomalies are most common in the extremities and central nervous system (CNS). In the extremities, they are usually multiple and may cause heart failure and hypertrophy of the involved limb.

A port wine stain never regresses and is best treated with laser photocoagulation. The treatment of a congenital arteriovenous fistula, although not completely satisfactory, consists of elastic compression, ligation of the involved vessels, embolization, or surgical excision.

TUMORS

Few ordeals are more devastating for young people and their families than childhood cancer. Cancer accounts for 11% of all childhood deaths. The frequency and distribution of malignant neoplasms in children differs markedly from that in adults. Leukemia (25%), CNS tumors (20%), and lymphoma (12%) predominate. Neuroblastoma and Wilms' tumors each account for 5% to 10% of pediatric cancers, followed by malignancies of the liver, bone, and other soft tissues.

Fortunately, the outlook for children with malignancies has improved markedly in the last two decades, largely as a result of multicenter clinical trials. Individual hospital data and outcomes collected through the Children's Oncology Group have generated uniform treatments for uncommon diseases. The pediatric surgeon almost always treats children with solid malignancies as a part of a multidisciplinary team that combines the use of surgery, chemotherapy, radiation therapy, and sophisticated diagnostic imaging. Each of these modalities of therapy has side effects that affect surgical therapy. For example, chemotherapy may cause renal dysfunction that affects fluid and electrolyte therapy in the perioperative period. Radiation has an effect on wound healing that must be considered in surgical planning. Secondary malignancies can occur as a consequence of therapy, and pediatric surgeons are often involved in the management of these problems.

Vascular access devices offer a substantial advantage in children with many types of cancer. These catheters are used to administer chemotherapy, IV nutrition, and blood products, as well as to sample blood. Some catheters (e.g., Hickman, Broviac) have a subcutaneous cuff and external tubing. Others (e.g., Port-A-Cath) are completely internalized and have implanted subcutaneous reservoirs that are easily accessed percutaneously with a special needle. These implanted devices are associated with a lower infection rate and are less limiting to patient activities when not in use.

Neuroblastoma

Neuroblastoma is the most common extracranial solid tumor of childhood. It has the unique ability to undergo maturation to a benign form, ganglioneuroma, or to spontaneously regress altogether.

Pathophysiology

The tumor is derived from embryonal neural crest tissue. It arises anywhere in the sympathetic nervous system. Three-quarters of neuroblastomas are intra-abdominal. Of these, most arise from the adrenal medulla. Other sites include the posterior mediastinum, neck, and brain. Most children with neuroblastoma excrete catecholamines, and their breakdown products can be found in the urine.

Clinical Presentation and Evaluation

One-half of neuroblastomas occur in the first 2 years of life, and 90% are found by the time a child is 8 years old. An abdominal mass is the presenting feature in most patients. Tumors of the mediastinum may produce respiratory distress, may cause Horner's syndrome because of involvement of the stellate ganglion, or may be noted incidentally on chest x-ray. Paraplegia can occur if there is extension through the intervertebral foramina with compression of the spinal cord. Systemic symptoms are common and include fever, weight loss, failure to thrive, anemia, and hypertension. Most children have metastases at diagnosis, with the most common sites of spread being bone, bone marrow, lymph nodes, liver, and subcutaneous tissue.

A child with a suspected neuroblastoma undergoes studies that include ultrasonography, CT or MRI scan, bone scan, bone marrow aspiration, and measurement of urinary catecholamines. An MRI is performed preoperatively if intraspinal extension is suspected. Several staging systems have been proposed to specify the extent of disease and the completeness of surgical resection. Tumor specimens are examined for histology, karyotype, and genetic analysis. Prognostically positive features include favorable nuclear and stromal histologic characteristics (Shimada classification), DNA aneuploidy, and lack of amplification of the *N-myc* oncogene.

Treatment

Therapeutic protocols are based on the child's age, tumor location and characteristics, and extent of disease. Surgical resection remains the mainstay of treatment and is currently the only method of cure. In cases in which tumor recurrence is likely or there is residual cancer, postoperative radiation and multiple-agent chemotherapy are usually indicated. For advanced disease with an unresectable tumor, chemotherapy may be given initially to shrink the lesion and permit subsequent resection. Bone marrow transplantation rescue has been used after massive chemotherapy and total body irradiation, with prolonged relapse-free survival. Immunotherapy is being evaluated as well.

Prognosis

The overall survival rate is 40% to 50%, but it depends greatly on the age of the patient and the site and characteristics of the tumor. The survival rate for infants less than 1 year of age is 84%, but it is only 42% for children older than 1 year. Children with localized, completely resected disease have a 90% survival rate. However, for those with metastatic disease, the survival rate is less than 20%. An unusual form of this disease occurs in infants younger than 1 year of age who have metastases limited to the liver, bone marrow, and skin. The survival rate for these children is approximately 80%, even with little or no treatment.

Nephroblastoma (Wilms' Tumor)

Pathophysiology

Nephroblastoma, or Wilms' tumor, is an embryonal neoplasm of the kidney. It is often associated with other anomalies (e.g., hypospadias, hemihypertrophy, and aniridia [congenital absence of the iris]). The tumor occurs bilaterally in approximately 10% of patients, is often familial, and is associated with a deletion at the 11p13 and 11p15 chromosome site.

Clinical Presentation and Evaluation

Most children with Wilms' tumors are 1 to 5 years old. They usually have an asymptomatic abdominal mass. Occasionally, they have abdominal pain, hematuria, or hypertension, but systemic manifestations (e.g., fever, anorexia, weight loss) are much less frequent than in children with neuroblastoma. Metastases are also less common and tend to occur in regional lymph nodes and in the lungs. Wilms' tumors may also invade the renal vein and extend into the inferior vena cava. Investigations include ultrasonography and CT scans of the abdomen and chest (Figure 23-26).

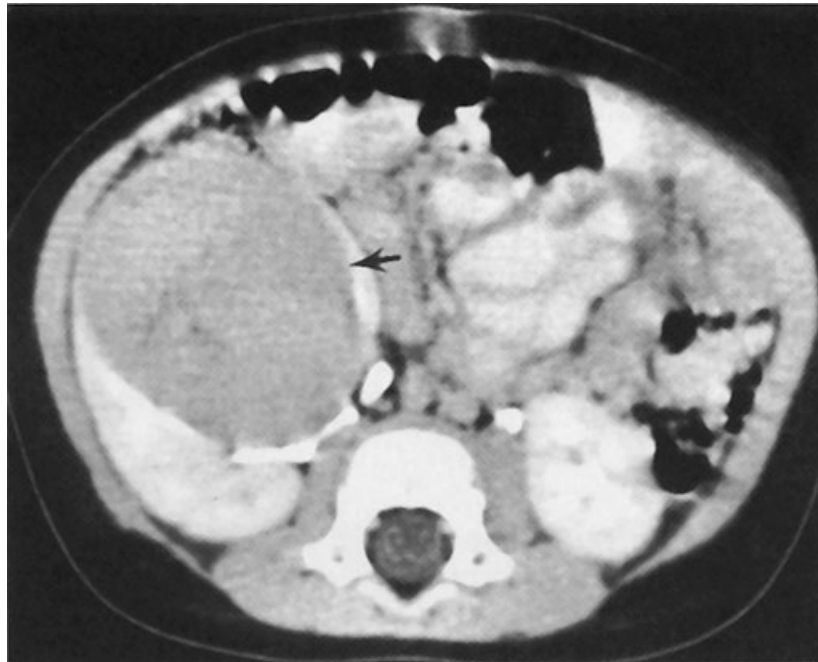

Figure 23-26 Large Wilms' tumor of the right kidney (arrow) seen on computed tomography. (From Lawrence PF. *Essentials of Surgical Specialties*. 3rd ed. Philadelphia, PA: Lippincott Williams & Wilkins; 2007.)

Treatment

Resection of the tumor as a total or partial nephrectomy is the mainstay of treatment. Preoperative chemotherapy is given initially for unresectable tumors. Most children receive chemotherapy postoperatively. Radiation therapy is added for those with unfavorable histology, residual tumor, or metastatic disease. Children with bilateral Wilms' tumors usually undergo partial nephrectomies and chemotherapy in an effort to preserve renal tissue.

Prognosis

Survival depends on the stage, size, and histologic type of the tumor, and on patient age. Younger children fare better, and the long-term survival rate for patients with localized tumors is more than 90%. Even for those with extensive disease and unfavorable histology, it is more than 50%.

Teratomas

Teratomas are neoplasms that originate early in embryonic cell division, yet they can manifest at any age. It is unclear whether they arise from germ cells or from other totipotent embryonic cells. Teratomas often occur in the gonads or near the midline of the body, where undifferentiated cells might be found. They contain a

wide spectrum of tissue types of varying degrees of differentiation, and they may be benign or malignant. Benign teratomas produce symptoms by compressing adjacent organs or by torsion. Malignant teratomas may invade and metastasize.

The most common locations for teratomas in children are the sacrococcygeal region and the ovary. Other sites are the neck, anterior mediastinum, retroperitoneum, testes, and CNS. Operative resection is curative for benign teratomas. Patients with malignant teratomas usually undergo resection followed by chemotherapy, but recurrences and metastases are common.

Sacrococcygeal teratoma is the most common tumor found in neonates. It occurs predominantly in girls and can be massive (Figure 23-27A, B). It arises from the coccyx and usually has an external component that is covered with skin. It may also have a significant internal portion that extends in front of the sacrum and enters the pelvis. Rarely, the entire tumor is internal, with no visible abnormality. Initial treatment involves surgical resection, which is curative in benign sacrococcygeal teratomas. The outlook for cure and for normal function in these patients is excellent. However, survival after malignant transformation is unlikely. Sacrococcygeal teratomas are increasingly diagnosed in utero. Delivery by cesarean section is recommended for large tumors because rupture with exsanguination can occur during vaginal delivery.

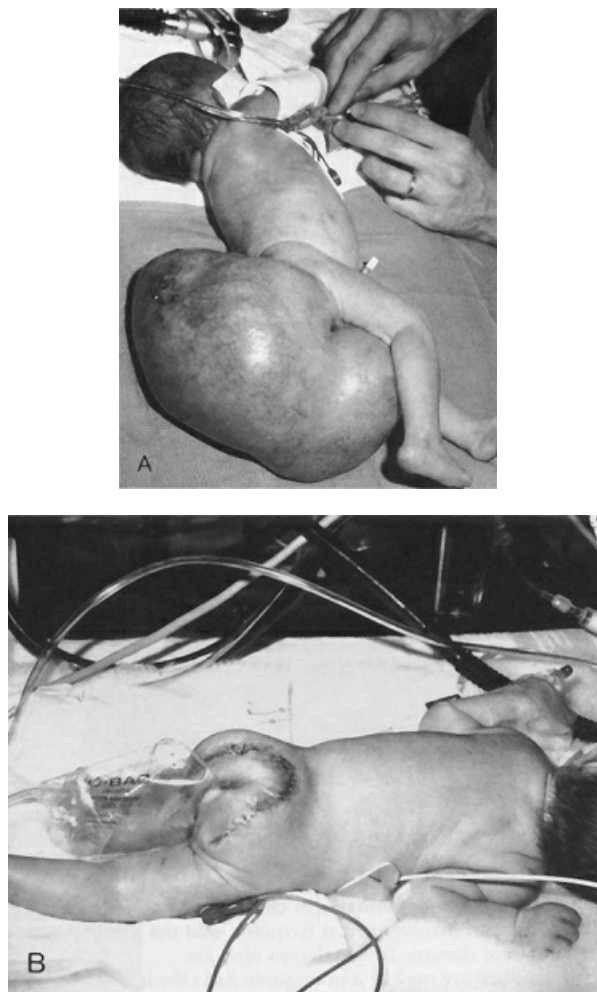

Figure 23-27 A, A sacrococcygeal teratoma in a newborn infant displacing the anus anteriorly. B, The same infant postoperatively. (From Lawrence PF. *Essentials of Surgical Specialties*. 3rd ed. Philadelphia, PA:

Lippincott Williams & Wilkins; 2007.)

Hepatic Tumors

Tumors of the liver are the third most common abdominal malignancy in childhood, after neuroblastomas and Wilms' tumors. Approximately three-fourths of hepatic neoplasms in children are malignant.

Malignant Tumors

The most common malignant tumors are hepatoblastoma and hepatocellular carcinoma. Hepatoblastoma is more common and is typically found in children younger than 3 years of age.

Patients with liver tumors usually have an abdominal mass that is often associated with discomfort, anorexia, weight loss, and occasionally jaundice. Serum α -fetoprotein levels are usually elevated. Hepatocellular carcinoma usually occurs in older children, is more invasive, and is more often multicentric. Resection is the treatment of choice and may follow a course of chemotherapy if the tumor is initially unresectable. Liver transplantation should be considered for unresectable hepatoblastomas without metastases. The survival rate for patients with hepatoblastoma is more than 50%. It is substantially lower for those with hepatocellular carcinoma.

Benign Tumors

Hemangiomas are the most common benign tumors of the liver in children. Other benign liver lesions in children are adenomas and focal nodular hyperplasia. Hemangiomas appear as dilated vascular spaces and may be solitary or multiple. They are sometimes accompanied by cutaneous hemangiomas and may produce congestive heart failure and platelet trapping. Asymptomatic hepatic hemangiomas are best left alone; many spontaneously regress. Symptomatic lesions are treated with propranolol, which induces regression, although embolization, ligation of the hepatic arteries, or surgical resection are sometimes required. Digitalis and diuretics may be beneficial for heart failure.

Rhabdomyosarcoma

Rhabdomyosarcoma is the most common soft-tissue sarcoma in children, accounting for approximately 4% of pediatric malignancies. Rhabdomyosarcomas are a diverse group of tumors, derived from primitive mesenchymal cells that may occur anywhere in the body. The embryonal type, found mostly in infants and young children, tends to occur in the genitourinary tract, head and neck, and orbit. The alveolar type occurs in older children and usually involves the trunk and extremities. These tumors invade locally and metastasize by lymphatic and hematogenous spread. The clinical presentation depends on the site of disease, but often consists of an asymptomatic mass. Careful planning, including imaging studies, must be done before the biopsy to allow for subsequent excision. Multimodal therapy now allows for much less radical therapy than was advocated in the past. DNA fusion status, anatomic location, nodal status, and size are the important prognostic features of this tumor, with overall survival rates ranging from 90% for orbital lesions to 65% for extremity lesions.

TRAUMA

Trauma is the leading cause of childhood mortality, potential years lost, and medical cost in developed countries. In fact, trauma accounts for more fatalities than all other causes combined. Every year, there are 12,000 children killed in the United States by injuries, over 50,000 are permanently disabled, and 9.2 million are temporarily incapacitated and require emergency room evaluation. According to the Centers for Disease Control, the lifetime medical cost (treatment and rehabilitation) of unintentional injury of children is over \$77 million and the total work loss cost (wages, benefits, etc.) is approximately \$12 billion. Differences in leading causes of death exists between infants (suffocation), children 1 to 4 years of age (drowning), and those over 5 years of age (motor vehicle collisions). Racial and ethnic disparities exist in injury-related mortality. It is estimated that 90% of injuries are predictable and preventable and thus the term “accident” may longer be appropriate.

Since 1992, the National Center for Injury Prevention and Control has funded research for injury prevention and developed strategies for control of these preventable harms. Focused efforts to reduce injuries include decreasing water heater temperatures, adding trigger locks to prevent accidental gun discharge, the use of bike helmets and safety glasses, the softening of playground services, and the construction of sidewalks for safety while walking. The treatment that young trauma victims receive determines whether they survive and if they will have permanent disabilities. To ensure the best outcome, children with serious injuries should be transported to specialized trauma centers. The most effective means for reducing deaths and disability from childhood trauma is by prevention through education and legislation.

Differences in Trauma Care between Adults and Children

Many of the basic principles of trauma care are the same in children and adults, but there are important differences, as follows:

1. Blunt trauma predominates in children, where there are often multiple injuries, and the extent of internal damage is not always obvious on initial evaluation.
2. Hypoxia is the most common cause of cardiac arrest in the injured child. Prompt management of the airway and breathing are of the highest priorities.
3. Hypotension is not a sensitive sign for shock. Children can compensate very effectively for hypovolemia by increasing their peripheral vascular resistance and heart rate. Hypotension develops only after a loss of 30% to 40% of the total blood volume.
4. Children are more vulnerable to head injury because the head is relatively large and poorly stabilized. The subarachnoid space is relatively smaller and less protective of the brain.
5. Children are at greater risk for hypothermia because of their proportionately larger body surface areas.
6. The young skeleton is quite flexible and more readily transmits applied forces. Children may therefore sustain major internal damage without overlying fractures.
7. Injury to the epiphyseal growth plate can result in growth inhibition and deformity.
8. Gastric distention is more common in children because they tend to swallow air. This may compromise respiration, promote aspiration, or mimic significant intra-abdominal injuries.

Evaluation of the Injured Child

The first priority of management involves the primary survey and ABC (Airway, Breathing and Circulation) of resuscitation, focusing on life-threatening conditions of the airway, breathing, and circulation. The secondary survey, which is a more complete evaluation, then follows.

Primary Survey

The initial ABCs include the following principles:

1. Airway evaluation and maintenance are the top priority. The airway is cleared of blood, vomitus, and debris and positioned in such a way that the tongue and soft tissues do not obstruct. An endotracheal tube may be required. In the rare instance in which an airway is needed and orotracheal intubation is not possible, surgical cricothyroidotomy is recommended in children over 10 years of age and needle cricothyroidotomy in those under 10.
2. The neck must be immobilized until a cervical spine injury is ruled out.
3. Supplemental oxygen is provided, and breathing is supported by positive pressure ventilation if necessary. A tension pneumothorax should be decompressed immediately by needle aspiration, after which a chest tube is placed.
4. The circulation must be supported. External bleeding is controlled by direct pressure. Large-bore IV catheters are inserted. For children younger than 3 to 5 years of age in whom emergency IV access cannot be obtained, an intraosseous route below the tibial tuberosity or through the upper femur using a bone marrow or spinal needle is temporarily acceptable for fluid infusion. Blood samples are sent for type and cross-matching, a CBC, and an amylase level. Lactated Ringer's solution may be administered rapidly in 20 mL/kg boluses. If the patient does not improve with three such infusions, blood transfusion is indicated and surgical intervention must be considered.

Further resuscitation at this time includes the placement of monitoring devices (ECG, pulse oximeter, temperature probe), a nasogastric tube to decompress the stomach (if there is a risk of cribriform plate injury, the tube may be placed through the mouth), and a Foley catheter to obtain urine for analysis and to monitor the output as a guide to further resuscitation. A contraindication to the insertion of a Foley is injury to the urethra, as evidenced by blood at the urethral meatus or a hematoma at the prostate on rectal examination. Unstable fractures are splinted and open wounds are covered.

Secondary Survey

Following the primary survey and general resuscitation, a more detailed, head-to-toe physical examination (the secondary survey) is completed. X-rays of the chest and pelvis are usually taken early in the resuscitation phase. Later, films of the remainder of the spine and extremities may be obtained, as indicated by the mechanism of injury and findings on physical examination. CT scans are obtained if needed. A decision must be made as to whether an urgent operation is needed or if the child should be transported to a suitable facility for further support and monitoring.

Head Injuries

Head injury is a major cause of death of injured children. A CT scan provides excellent anatomic definition

and should be obtained promptly for any suspected injury. Localized intracranial hematomas require immediate surgical drainage. More commonly, a cerebral contusion occurs, possibly resulting in diffuse edema that can raise intracranial pressure and impair brain perfusion. Oxygen delivery to the brain is optimized by maintaining good blood pressure and oxygen saturation and controlling the intracranial hypertension. Intracranial pressure is minimized by mild hyperventilation to produce hypocapnia (which limits cerebral vasodilation), liberal use of sedation and 3% normal saline, upright posture, and drainage ventriculostomy. Continuous intracranial pressure monitoring is helpful in children with unreliable exams. Compared with adults, children have an enhanced ability to recover from severe head trauma. Inpatient rehabilitation stays maximize functional outcomes.

Chest Injuries

Although thoracic trauma occasionally requires immediate, dramatic intervention, most injuries to the chest can be managed nonoperatively with chest tube drainage and supportive care. Indications for surgery are massive, continued blood loss, uncontrolled air leaks through chest tubes, pericardial tamponade, and suspected injury to the esophagus, diaphragm, and great vessels. Pericardiocentesis can be lifesaving for tamponade but should always be followed by operative repair of the underlying cardiac injury. Pulmonary contusions are very common in children following blunt trauma and appear as focal or diffuse infiltrates on chest x-ray, often in the absence of rib fractures. Treatment consists of respiratory support as needed. Recently, rib plating has been recommended in older children, with multiple rib fractures causing a flail chest.

Abdominal Injuries

Abdominal surgery following trauma is required for a child with a distended, tense abdomen or free intraperitoneal air on x-ray, because these findings indicate either massive intra-abdominal bleeding or a perforated viscus. In other stable-injured patients, if abdominal injury is suspected, a CT scan is indicated (Figure 23-28). CT scans can reliably identify intraperitoneal blood, intraperitoneal free air, and solid organ injuries that may be the source of bleeding. A laparotomy is usually not necessary for intra-abdominal bleeding. If the child can be stabilized with IV fluids and transfusions, close observation is prudent. Diagnostic peritoneal lavage is rarely performed. Focused assessment with sonography for trauma is now commonplace in most pediatric emergency departments. Every effort should be made to salvage a ruptured spleen, whether surgery is required or not, because children are particularly susceptible to overwhelming postsplenectomy sepsis. Intravascular embolization through interventional radiology remains an important adjunct in cases of splenic, hepatic, and pelvic hemorrhage. Previously, children managed nonoperatively required obligatory days of bedrest on the basis of the grade of injury; however, current evidence has shifted attention to physiologic performance as a better guide.

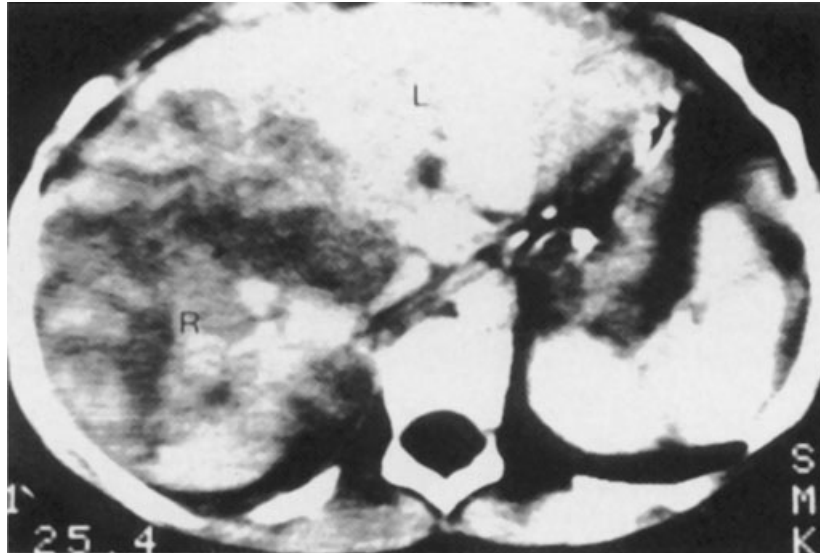

Figure 23-28 Computed tomography from a 7-year-old girl with intrahepatic hemorrhage from an automobile accident. (From Lawrence PF. *Essentials of Surgical Specialties*. 3rd ed. Philadelphia, PA: Lippincott Williams & Wilkins; 2007.)

Urinary Tract Injuries

Trauma to the urinary tract usually produces hematuria, which is an indication to perform a CT scan. Most injuries are minor and resolve with observation. Surgical repair is necessary if there is any extravasation of urine from the kidneys or intraperitoneal bladder and for injuries of the major renal vessels. The presence of gross blood at the urethral meatus requires the performance of a urethrogram to rule out a urethral injury before inserting a Foley catheter.

Burns

After the automobile, burns are the second most common cause of accidental death in children. One-third of burn injuries are caused by child abuse. Major burns produce a profound physiologic insult to the child. The burned individual rapidly develops severe hypovolemia from evaporative loss through the damaged skin barrier and from the seepage of plasma into the tissues through leaky capillaries. There is a marked hypermetabolic state, and multiple organ failure frequently supervenes. Infection is a constant threat. Children with significant burns should be cared for in a specialized burn center.

Clinical Findings

Burns are classified according to their depth, as follows:

1. First degree: Involves epidermis only and produces erythema, as in sunburn.
2. Second degree: Involves partial thickness of dermis while sparing enough epidermal appendages to allow spontaneous healing. Wounds are characterized by painful blistering.
3. Third degree: Necrosis of full-thickness dermis, including the epidermal appendages. Skin is leathery with no sensation.

When calculating the percentage of body surface area burns in young children, the Rule of Nines used for adults does not apply. The Lund and Browder chart (Figure 23-29) may be used to estimate burn size according to the age of the child and should include all second- and third-degree burns. Hospital admission is advised if a second-degree burn involves more than 10% of body surface area or a third-degree burn covers more than 2%. Inpatient care is also recommended for significant burns of the hands, feet, face, or perineum and in children under 2 years of age.

Estimation of Size of Burn by Percent

☐ COLOR IN THE BURN

ANTERIOR POSTERIOR

CALCULATE EXTENT BURN

	ANTERIOR	POSTERIOR
Head	H ₁	H ₂
Neck		
Rt. Arm		
Rt. Forearm		
Rt. Hand		
Lt. Arm		
Lt. Forearm		
Lt. Hand		
Trunk		
Buttock	(R)	(L)
Perineum		
Rt. Thigh	T ₁	T ₄
Rt. Leg	L ₁	L ₄
Rt. Foot		
Lt. Thigh	T ₂	T ₃
Lt. Leg	L ₂	L ₃
Lt. Foot		
SUBTOTAL		
% TOTAL AREA BURNED		%

CIRCLE AGE FACTOR	PERCENT OF AREAS AFFECTED BY GROWTH AGE					
	0-1	1-4	5-9	10-14	15	Adult
H (1 or 2) = 1/2 of the Head	9 1/2	8 1/2	6 1/2	5 1/2	4 1/2	3 1/2
T (1, 2, 3, or 4) = 1/2 of a Thigh	2 3/4	3 1/4	4	4 1/4	4 1/2	4 3/4
L (1, 2, 3, or 4) = 1/2 of a Leg	2 1/2	2 1/2	2 3/4	3	3 1/4	3 1/2

Figure 23-29 Modified Lund and Browder chart. Only second and third-degree burns should be used in the

calculation. (From Lawrence PF. *Essentials of Surgical Specialties*. 3rd ed. Philadelphia, PA: Lippincott Williams & Wilkins; 2007.)

Treatment

Minor burns are treated by debridement of devitalized tissue, antimicrobial cream, and occlusive dressings. Intact blisters are generally left alone. The wound should then be washed and dressed once or twice a day at home. Scrupulous care is necessary, because infection can convert a partial-thickness injury into full-thickness necrosis.

Major burns are treated with full-scale resuscitative efforts. Burns are cleansed and dressed. Silver-containing products are the norm for prevention of infection. Bronchoscopy and pulmonary support may be needed for inhalational injuries. Analgesia should be provided. Circumferential third-degree burns impair distal perfusion to an extremity or limit respiration. Emergency escharotomy is necessary.

Fluid resuscitation should always be adjusted to the responses of the patient. However, several formulas provide initial guidelines. The Parkland formula is as follows:

- Lactated Ringer's solution is administered at 4 mL/kg per % burn for 24 hours, with half being given in the first 8 hours.
- Colloid is usually started after 24 hours, when capillary integrity is improved.
- Enteral fluids and nutrition are administered as soon as the ileus resolves.

Full-thickness burns are surgically excised and covered within several days of injury, to restore normal physiology and prevent infection. Coverage may be provided with partial-thickness autografts or temporarily with pigskin or cadaveric grafts. For large burns, multiple staged excisions are necessary.

Rehabilitation may be prolonged and often includes a compressive, elastic garment that is worn for months in order to limit hypertrophy of the burn scar. Graft contracture is common, especially in burns crossing joints, and may require revision as the child grows. Psychological problems are common and must be fully addressed.

Child Abuse

The incidence of child abuse is unknown but may be increasing. Certain elements of the history and clinical examination should raise the suspicion of intentional injury. These features are itemized in Table 23-10. The physician must treat the injuries medically, admit the child to the hospital for protection, consult the forensics team, and contact the proper authorities.

TABLE 23-10 Child Abuse: Suspicious Clinical Features

History

Discrepancy between history and physical findings

Prolonged delay before seeking medical care

Recurrent trauma

Inappropriate parental response to child or medical advice

Examination

Child is overly fearful or withdrawn

Sharply demarcated burns in unusual areas

Long bone fractures in children <3 y

Trauma in genital or perianal areas

Multiple old scars or healed fractures

Bizarre injuries (e.g., bites, cigarette burns, rope marks)

Foreign Body Aspiration and Ingestion

Young children put all manner of objects into their mouths, some of which are aspirated or ingested. Among children under the age of 4 years, aspirated and ingested foreign bodies are among the top four causes of accidental death.

Aspiration

An aspirated object that completely obstructs the larynx will rapidly lead to suffocation unless it is coughed out or promptly removed. A smaller object that passes through the larynx usually lodges in a main bronchus. Complete obstruction will cause atelectasis as air is absorbed distally, and pneumonia often results. In contrast, partial obstruction of a bronchus produces hyperinflation distally through a ball valve effect, as the airway collapses around the object during expiration and excessive air is trapped.

Clinical Manifestations

Choking and coughing may or may not occur. Once these symptoms subside, the patient frequently produces unilateral wheezing or decreased air entry on the affected side. A chest x-ray will rarely reveal a radiopaque foreign body but often demonstrates hyperaeration of the involved lung or lobe. Expiratory films and fluoroscopy are very helpful, because expiration exaggerates the hyperinflation and produces a mediastinal shift in the opposite direction (Figure 23-30).

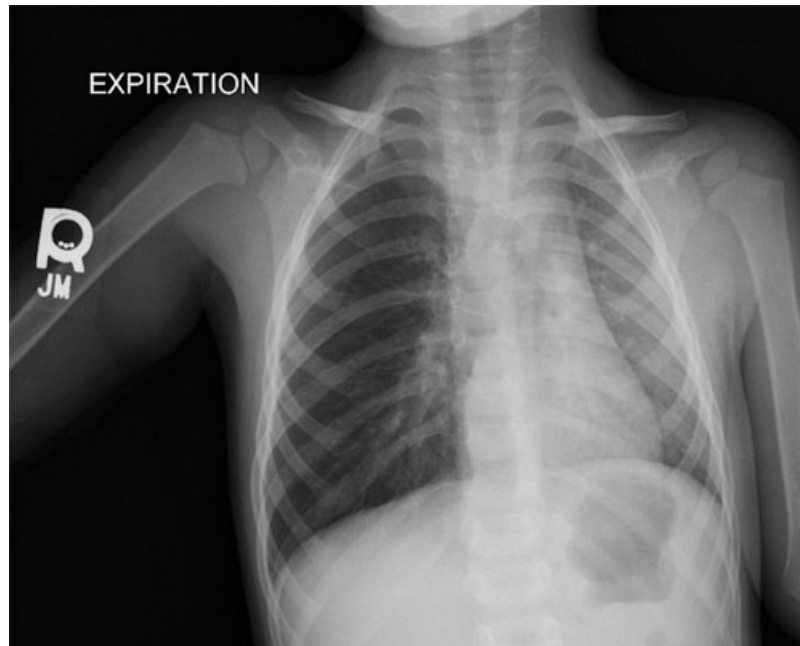

Figure 23-30 Expiratory film of a child with peanut aspiration. Film reveals hyperexpansion of the right chest and mediastinal shift to the left.

Treatment

If there is any suspicion of foreign body aspiration, rigid bronchoscopy is performed under general anesthesia and any object identified is removed. Close communication with pediatric anesthesia is critical for minimizing laryngospasm and bronchospasm while optimizing outcomes.

Ingestion

Most foreign objects, even sharp ones, that are swallowed will reach the stomach and pass unimpeded through the GI tract (Figure 23-31). More commonly, a coin (or other smooth object) is swallowed that can become lodged along the esophagus, particularly at the cricopharyngeus (Figure 23-32A). Drooling and mild chest pain are common. Timely endoscopy is recommended and is curative.



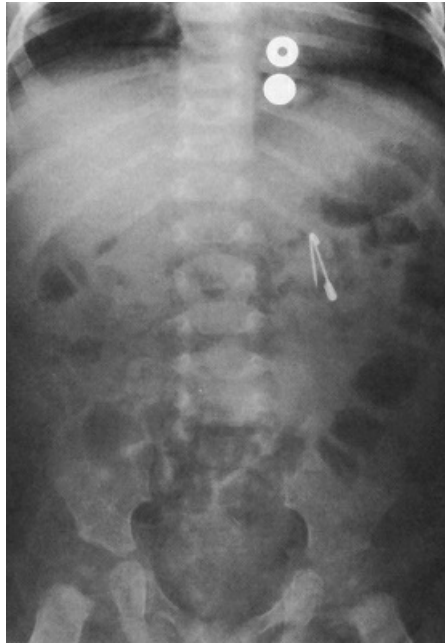

Figure 23-31 Abdominal radiograph of an infant with a swallowed sharp foreign object that passed uneventfully. (From Lawrence PF. *Essentials of Surgical Specialties*. 3rd ed. Philadelphia, PA: Lippincott Williams & Wilkins; 2007.)

An exception to the above-mentioned recommendations concerns swallowed alkaline disc batteries, which can leak and cause local necrosis. To avoid complications, including esophageal perforation, emergent removal is required. Although similar in appearance to a less-harmful coin, a seasoned practitioner will note the double lucency sign of a disc battery (Figure 23-32B). If the battery passes beyond the esophagus, expectant observation is still warranted, but if it fails to advance beyond the stomach for 24 hours, or the same area of intestine for a week in spite of purgatives and enemas, removal is indicated.



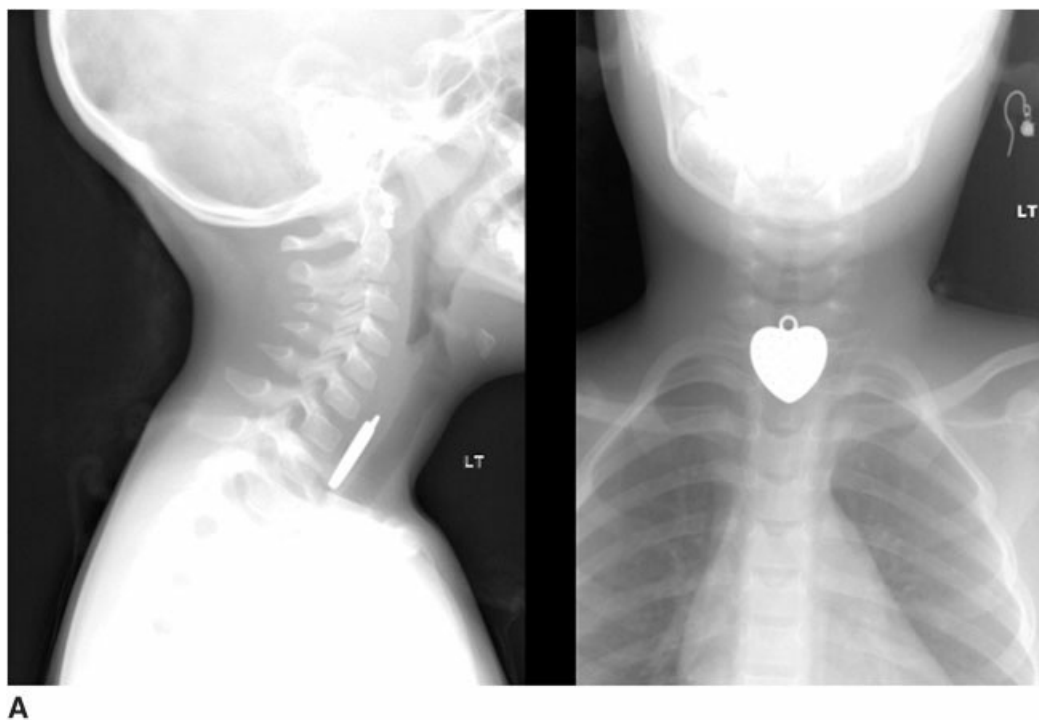

A



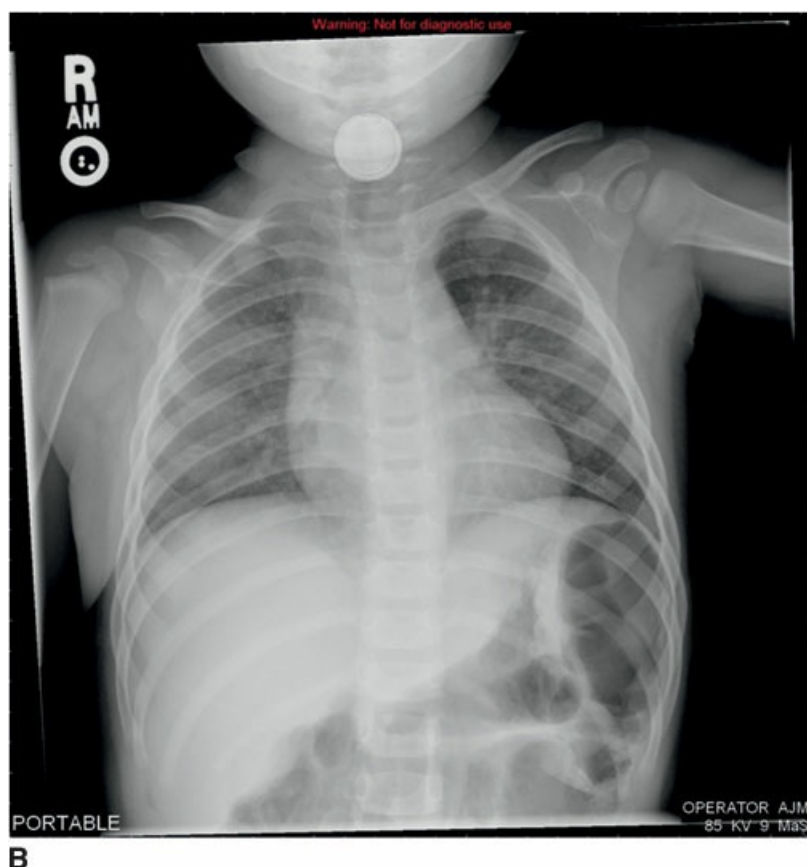

Figure 23-32 A, A preschooler who ingested a heart-shaped pendant B, A toddler with watch button battery ingestion. Note “double ring” lucency.

Caustic substances may be ingested accidentally by young exploring children or purposely by adolescents in a suicide attempt. Strong alkalis (such as lye), which penetrate tissues deeply and produce liquefaction necrosis, predominantly injure the esophagus. Acid causes a surface coagulation necrosis that tends to limit deeper penetration of the esophagus and more frequently damages the stomach. All patients who potentially have ingested corrosive substances require prompt evaluation. For severe injuries, airway control and fluid resuscitation may be necessary. Rarely, emergency surgery is required for peritonitis or mediastinitis, which are indicative of full-thickness necrosis. Otherwise, endoscopy is indicated to assess the degree of injury. Although the approach is controversial, significant esophageal burns are usually treated with steroids and antibiotics. A feeding tube is passed for enteral nutrition and to maintain access through the length of the esophagus if subsequent stricture dilatation is necessary. The rare stricture that is resistant to dilatation is treated surgically by esophageal replacement with either a gastric or colon interposition. Patients who have sustained caustic strictures to the esophagus are at an increased risk for later development of esophageal carcinoma.

Regulatory Consideration and Resource Allocation

Across the modern healthcare environment, there is increasing momentum away from simply producing care toward a focus on the quality of the care provided and institutional resources needed that surround the patient experience. Since 1913, the American College of Surgeons (ACS) has provided strong leadership on the

founding principles of improving care of surgical patients and the education of surgeons. The ACS Committee on Trauma is the oldest standing committee of the College and oversees a force of more than 3,500 Fellows who work to develop and implement meaningful programs for trauma care in local, regional, national, and international arenas. Since 1976, participating hospitals have been verified as level 1 to 3 trauma centers for a 3-year cycle on the basis of direct patient care, outreach, education, assessment of outcomes, and performance improvement. According to the *Resources for Optimal Care of the Injured Patient* (2014), the ideal trauma system includes all of the following components: prevention, access, emergency medical services care and transportation, acute hospital care, rehabilitation, and research activities.

More recently, the *Optimal Resources for Children's Surgical Care* (2015) has established standards required to improve the surgical care of children 17 years of age or younger. Similar to trauma verification, children's hospitals undergo a formal on-site, extensive chart and facility review and will receive appropriate designation (level 1 to 3). Additionally, many state legislatures across the United States have passed laws defining designation for neonatal intensive care units (NICUs). Although still evolving, the state regulatory agencies, through the governance of perinatal advisory councils, have created rules and criteria for NICU designation. Historically, these units would self-report their level of care; however, starting in 2016, an official process, including on-site review, is now the gold standard.

SUGGESTED READINGS

- Bhakta N, Liu Q, Ness KK, et al. The cumulative burden of surviving childhood cancer: an initial report from the St Jude Lifetime Cohort Study (SJLIFE). *Lancet*. 2017;390:2569–2582.
- Calder BW, Vogel AM, Zhang J. Focused assessment with sonography for trauma in children with blunt abdominal trauma: a multi-institutional analysis. *J Trauma Acute Care Surg*. 2017;83:218–224.
- Harbaugh CM, Lee JS, Hu HM, et al. Persistent opioid use among pediatric patients after surgery. *Pediatrics*. 2018;141(1). doi:10.1542/peds.2017-2439.
- Rotondo MF, Cribari C, Smith RS, eds. *Resources for the Optimal Care of the Injured Patient*. Chicago, IL: American College of Surgeons; 2014.
- Task Force for Children's Surgical Care. Optimal resources for children's surgical care in the United States. *J Am Coll Surg*. 2014;218:479–487.

Sample Questions

Questions

Choose the best answer for each question.

1. A referring NICU calls about a newborn baby with a CDH that they would like to transfer to your institution. All of the following are true, except:
 - A. Statistically speaking, this child most likely has a left-sided Bochdalek hernia.
 - B. Morgagni hernias often do not present in the newborn period.
 - C. An operating room should be available within 2 hours for emergent repair via a left subcostal incision.

- D. Pulmonary hypertension and pulmonary hypoplasia are responsible for the respiratory distress seen in these neonates.
- E. Many CDHs are diagnosed prenatally, and therefore, delivery can be planned to take place in a highly specialized center.
2. The most common type of EA is
- A. type A, pure EA with no fistula.
- B. type B, EA with a proximal tracheoesophageal fistula.
- C. type C, EA with a distal tracheoesophageal fistula.
- D. type D, EA with both a proximal and distal tracheoesophageal fistula.
- E. type E, “H-type” fistula; tracheoesophageal fistula without EA.
3. Which of the following is true about a baby with EA?
- A. An esophagram with contrast is required to make the diagnosis.
- B. Intubation and mechanical ventilation are preferred in order to protect the airway of a child with EA/TEF.
- C. Most neonates with type C EA/TEF require a gastrostomy tube and delayed repair.
- D. Postoperative complications include GER, anastomotic leak, tracheomalacia, and anastomotic stricture.
- E. “H-type” fistulas are always discovered in the newborn period because of severe respiratory failure and inability to swallow.
4. All of the following can be expected findings in newborns with congenital intestinal obstruction, except
- A. polyhydramnios.
- B. bilious emesis.
- C. abdominal distention.
- D. failure to pass meconium.
- E. renal failure.
5. If malrotation with midgut volvulus is suspected,
- A. the child can be referred to outpatient pediatric surgery clinic to be seen within the next 2 weeks.
- B. an emergent laparotomy is needed because of the risk of bowel ischemia and death.
- C. a Ladd’s procedure should be performed, which includes lysing Ladd’s bands, widening of the small bowel mesentery, and appendectomy.
- D. IV fluid resuscitation, OG tube decompression, and serial exams by the surgical resident are appropriate management strategies.
- E. both B and C.

Answers and Explanations

1. Answer: C

Surgical repair of a CDH is not emergent. In fact, emergent repair increases the stress on the newborn and results in increased morbidity and mortality. Repair should be delayed until signs of pulmonary hypertension have improved. Bochdalek hernias are four times more common than Morgagni hernias, and because of their location, Morgagni hernias often present later in life and sometimes can be relatively asymptomatic. Many birth defects can be identified on prenatal ultrasound, and a CDH is one of them. For more information on this topic, please see the section on Congenital Diaphragmatic Hernia.

2. Answer: C

A proximal atresia with a distal tracheoesophageal fistula is by far the most common type (85%). Pure atresia (type A) occurs in approximately 7% of cases, type B occurs in 2% to 3% of cases, type D occurs in 2% to 3% of cases, and type E occurs in 4% of cases. For more information on this topic, please see the section on Esophageal Atresia and Tracheoesophageal Fistula.

3. Answer: D

GER is common after repair of EA. Other complications include anastomotic leak, anastomotic stricture, and tracheomalacia. Diagnosis can often be made by an attempt at OG tube placement combined with a chest x-ray. Intubation and mechanical ventilation can make for an unstable situation because of positive pressure forcing air through the fistula and away from the lungs. H-type fistulas are often not discovered in the newborn period because the esophagus is in continuity. For more information on this answer, please see the section on Esophageal Atresia and Tracheoesophageal Fistula.

4. Answer: E

Not every child with GI obstruction will have these findings, but polyhydramnios, bilious emesis, abdominal distension, and failure to pass meconium are all common symptoms. Renal failure is unrelated to intestinal obstruction. For more information on this answer, please see the section on Congenital Gastrointestinal Obstruction.

5. Answer: E

Malrotation with midgut volvulus is the one diagnosis that is a true surgical emergency. Any delay can result in complete ischemia of all bowel supplied by the superior mesenteric artery (duodenum through mid-transverse colon). After counterclockwise rotation of the twisted bowel, a Ladd's procedure, which includes removal of the appendix, is performed because it no longer sits in the right lower quadrant. For more information on this answer, please see the section on Congenital Gastrointestinal Obstruction.

Plastic Surgery: Diseases of the Skin and Soft Tissue, Face, and Hand

Seung Ah Lee, Gregory R. D. Evans, and Gregory A. Greco

The field of plastic and reconstructive surgery is concerned with the reconstruction or improvement of the form and function of many areas of the body. Rarely can either form or function be sacrificed for the other, but one is often of greater concern. This chapter concentrates on reconstructive surgery that is required because of abnormalities of the skin and soft tissues. These abnormalities may be caused by trauma, malignancies, congenital deformities, or other diseases.

Because plastic surgery almost always involves the skin, this chapter begins with a review of the structure of the skin, the process of wound healing, and the reconstruction of large defects (see Chapter 7). These discussions are followed by sections on benign skin lesions, facial trauma, hand surgery, congenital deformities, acquired deformities, and, finally, aesthetic surgery. This type of surgery differs from reconstructive surgery because it is directed at the cosmetic improvement of normal structures.

SKIN STRUCTURE

The skin, or integument, is the largest organ of the body and completely envelops its surface. The skin is both the primary defense against the environment and the principal means of communicating with it. The skin also serves important functions in terms of homeostasis and thermoregulation. The integument is an indispensable organ: total destruction of the skin is incompatible with life.

The skin is divided into two embryologically distinct layers: the epidermis and the underlying dermis (Figure 24-1). The epidermis has five distinct strata, the cells of which all derive from the innermost of these strata, the stratum germinativum, or basal layer. Mitosis of this layer, with transformation of these cells as they migrate outward, forms the other strata of the epidermis. Located within the basal layer are the pigment-containing melanocytes. The epidermis is devoid of vasculature and receives its nourishment from the underlying dermis. Epidermal projections known as “rete pegs” extend down into the underlying dermis.

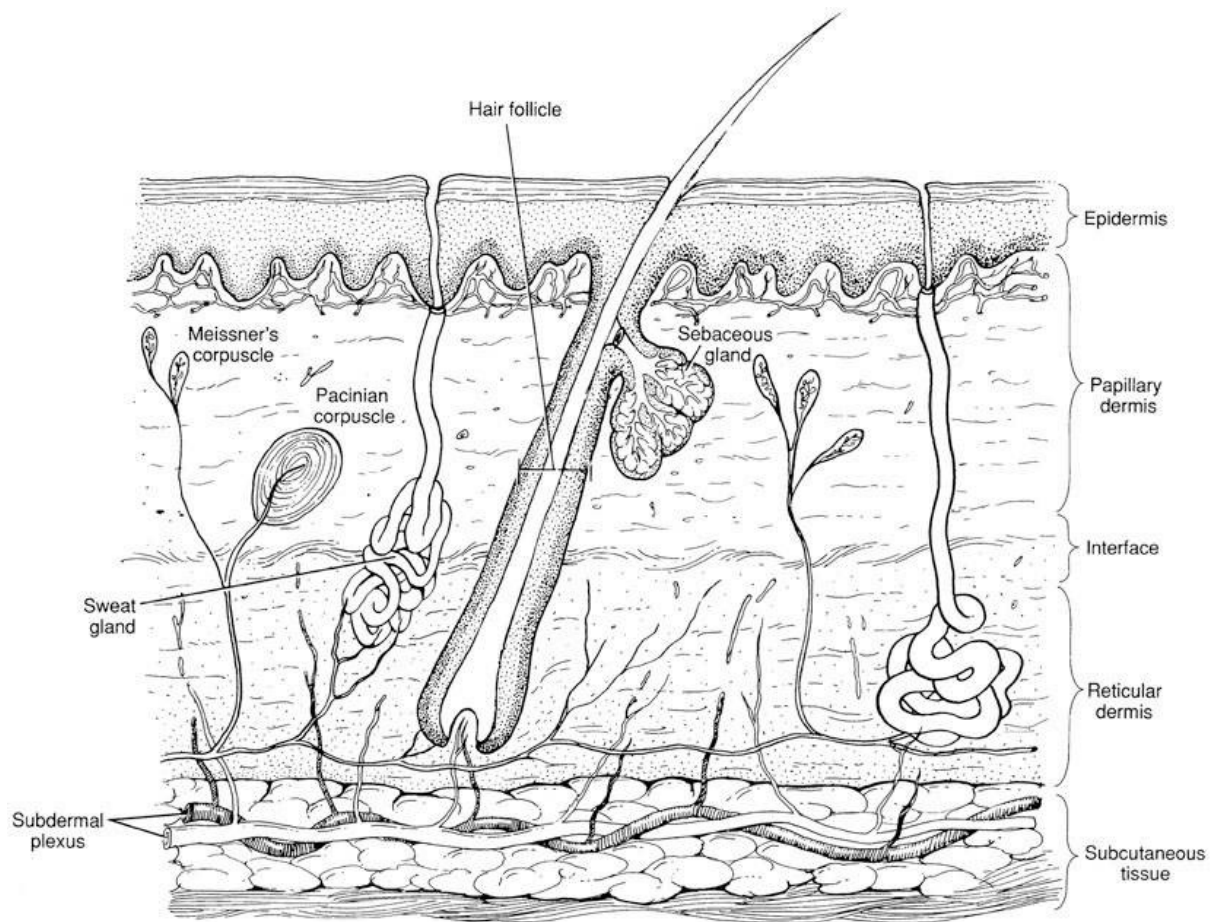

Figure 24-1 Cross-section anatomy of the skin. (From Lawrence PF. *Essentials of Surgical Specialties*. 3rd ed. Philadelphia, PA: Lippincott Williams & Wilkins; 2007.)

The dermis is 15 to 40 times thicker than the epidermis. It is divided into the thin papillary dermis, located beneath the epidermal rete pegs, and the thicker subjacent reticular dermis. The papillary dermis contains reticular and elastic fibers intermingled with a rich capillary network. The reticular dermis contains dense bundles of collagen parallel to the surface of the skin. This layer provides much of the tensile strength of the skin. Also contained within the dermis are pilosebaceous apparatus, eccrine and apocrine units, and important nerve end organs (e.g., pacinian and Meissner's corpuscles).

WOUND HEALING

Wound healing has three phases. The inflammatory or substrate phase is characterized by inflammation around the edges of the wound, a nonspecific reaction to any injury. Leukocytes remove debris and bacteria. Toward the end of this relatively brief phase, activated macrophages appear and direct the next phase. The inflammatory phase lasts approximately 3 days in wounds with little contamination but may be significantly prolonged in contaminated wounds. The second phase, the proliferative phase, is characterized by collagen production by fibroblasts. Tissue fibroblasts synthesize collagen at an increased rate for approximately 6 weeks in normal wound healing. This synthesis causes a rapid gain in wound tensile strength that peaks at the end of this phase (Figure 24-2). The third phase, the maturation phase, consists of the remodeling of collagen by the

formation of intermolecular cross links. This phase, which lasts 6 to 12 months, leads to a flatter, paler scar, with little increase in tensile strength through a dynamic balance of collagenolysis and collagen synthesis.

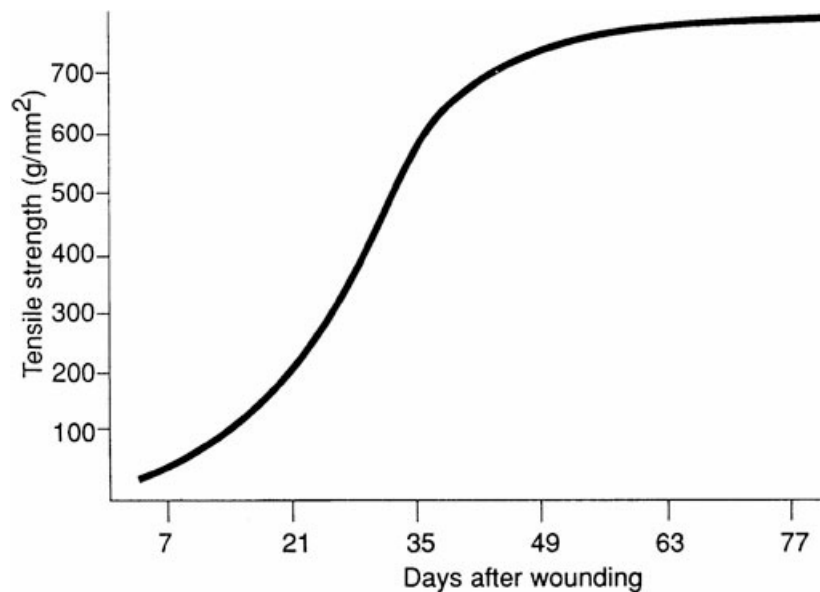

Figure 24-2 Wound tensile strength as a function of days. (From Lawrence PF. *Essentials of Surgical Specialties*. 3rd ed. Philadelphia, PA: Lippincott Williams & Wilkins; 2007.)

Wound healing is classified as healing by primary, secondary, or tertiary (delayed primary) intention. Healing by primary intention involves recent, clean wounds that are managed by suture repair. These wounds are first gently irrigated and debrided to minimize the inflammatory process. Debridement consists of removing foreign material and devitalized tissue. After debridement, the tissue planes are approximated accurately to provide optimal healing. At the peak of collagen synthesis, the scar is mildly inflamed. It is raised, red, and often pruritic. Over time, the scar flattens, thins, and becomes much lighter. The process takes at least 9 to 12 months in an adult and somewhat longer in a child. The final appearance of a scar depends on the initial injury, the amount of contamination and ischemia, and the method and accuracy with which the wound was closed. Wound healing is delayed by multiple factors, including impaired circulation, immunosuppression, infection, or inadequate nutrition. Absorbable sutures are usually used below the skin surface. Nonabsorbable sutures are used for the outer closure because they are less reactive (Figure 24-3).

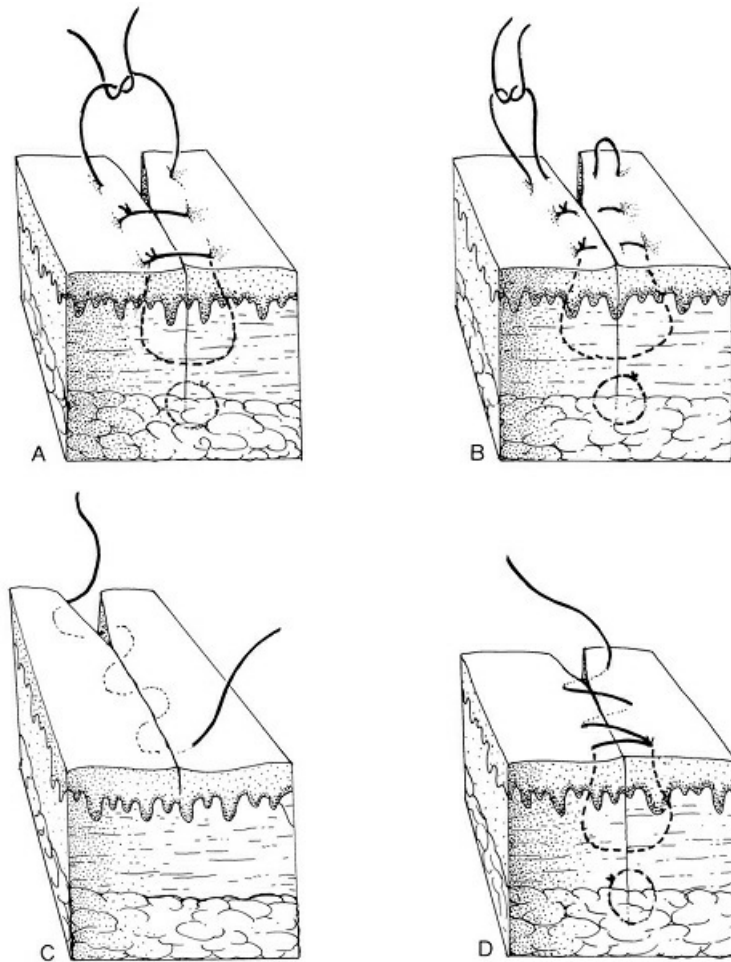

Figure 24-3 Techniques of skin closure. A, Simple interrupted sutures. B, Vertical mattress sutures. C, Running intracuticular (subcuticular) sutures. D, Continuous simple sutures. (From Lawrence PF. *Essentials of Surgical Specialties*. 3rd ed. Philadelphia, PA: Lippincott Williams & Wilkins; 2007.)

Wounds that are left open to heal without surgical intervention heal by secondary intention. This secondary closure is characterized by a prolonged inflammatory phase that persists until the wound is covered with epithelium. Wounds treated in this manner eventually heal, unless factors such as infection and foreign bodies are present. Epithelialization from the wound margins proceeds at approximately 1 mm/day in a concentric pattern. Wound contraction greatly reduces the size of the wound, although it never approaches the final appearance of a primarily closed wound. Healing by secondary intention is indicated in infected or severely contaminated wounds because abscess or wound infection rarely develops in an open wound.

Delayed primary closure, or healing by tertiary intention, involves the subsequent repair of a wound that was initially left open or was not repaired. This method is indicated for wounds with a high ($>10^5$) bacterial content (e.g., human bite), a long time lapse since initial injury, or a severe crush component with significant tissue devitalization. Successful closure depends on the cleanliness of the wound, the preparedness of the wound edges, and the absence of significant bacterial colonization ($<10^5$ bacteria/g tissue).

Abnormal healing may take the form of **hypertrophic scars** or **keloids**. Hypertrophic scars are raised, widened, and red. They may be pruritic, with tissue remaining within the boundaries of the scar (Figure 24-4A). Keloids have an abnormal growth of tissue that usually mushrooms over the edges of the wound and

extends outside the boundaries of the scar (Figure 24-4B). Keloids are more common in African Americans and Asians. Differentiating between the two scars is important because their treatment differs. A hypertrophic scar often improves with time or may be improved by surgical revision. A keloid may be made worse by revision and is treated with intralesional steroids, external pressure, radiation, or a combination of modalities (see Chapter 7).



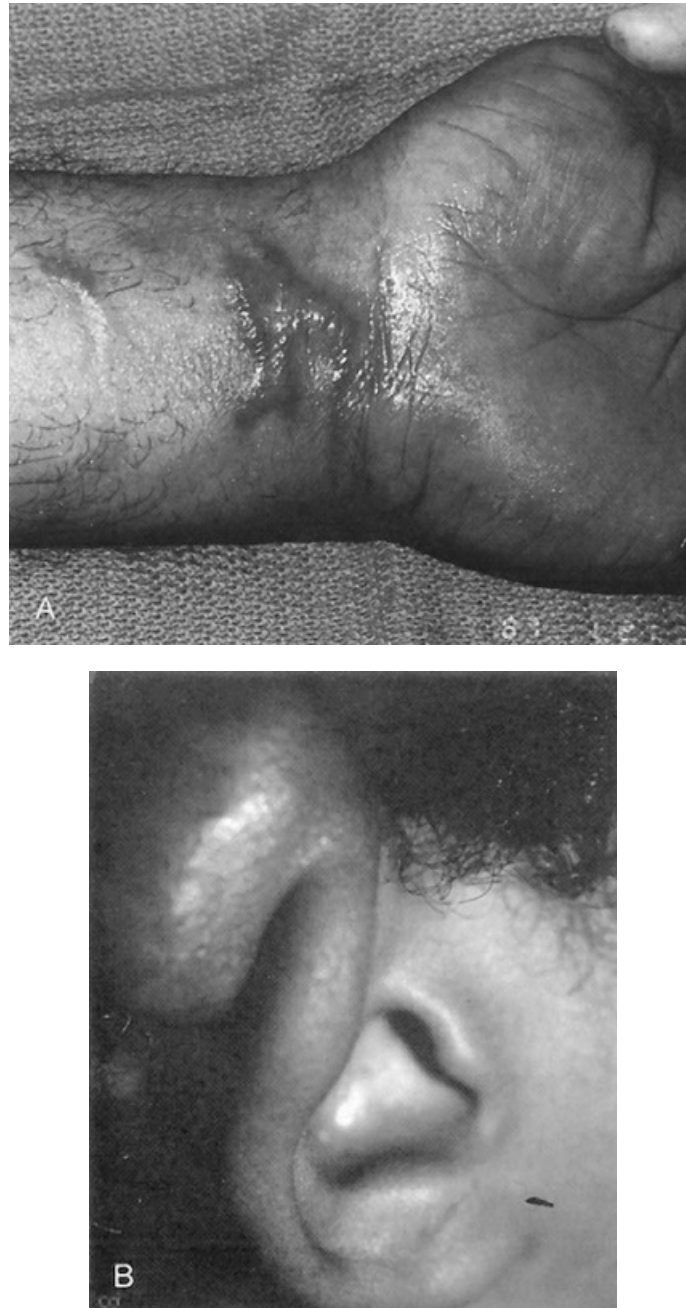

Figure 24-4 A, Hypertrophy of a scar on the volar wrist. The scar does not extend beyond the boundaries of the original scar. B, Keloid of a scar of the helical rim. The scar tissue mushrooms out beyond the boundaries of the original scar. (From Lawrence PF. *Essentials of Surgical Specialties*. 3rd ed. Philadelphia, PA: Lippincott Williams & Wilkins; 2007.)

Suture Material

Suture material, suture placement, and knot-tying are fundamental elements to a successful surgical outcome. Understanding the properties of suture material and becoming proficient in knot-tying are critical skills for most physicians, not just surgeons. Properly tying sutures requires a great deal of practice.

Types of Wounds and Their Treatment

Different wounds have specific causes and treatment guidelines.

Lacerations

Lacerations consist of cut or torn tissue. Care includes gentle handling of tissues. In addition, the wound should be cleansed of clots, foreign material, or necrotic tissue and irrigated with a physiologic solution (e.g., saline, lactated Ringer's solution). Administering a local anesthetic before the final cleansing is helpful. Once cleansed, lacerations are closed with an atraumatic technique, with care taken to avoid further crushing or injuring the tissues. Careful closure of wound margins gives the best chance for ideal healing with minimal scarring (Figure 24-5). Dressings should consist of sterile material that will protect the wound and absorb some wound drainage. Immobilization is helpful in complex extremity wounds.



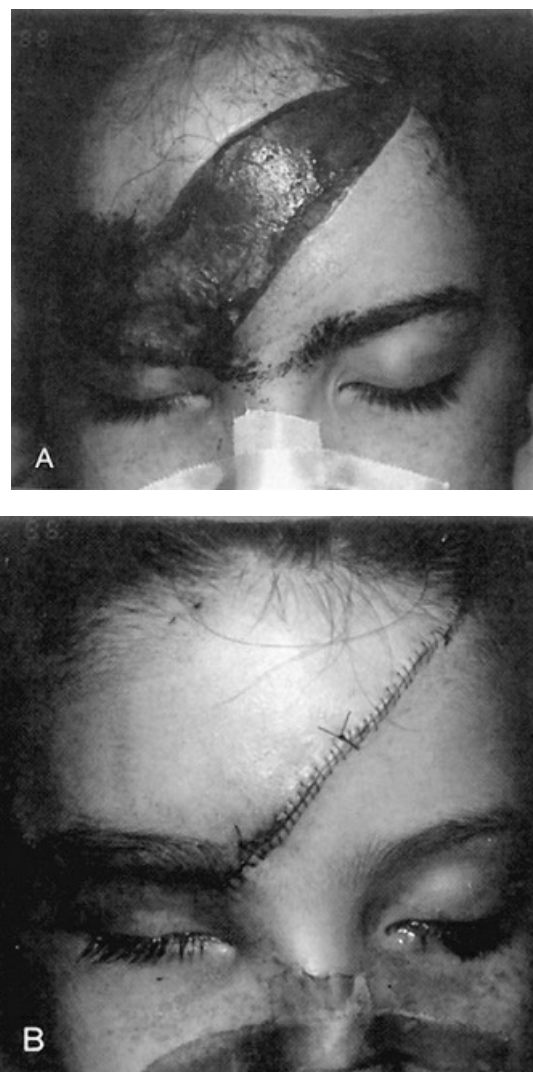

Figure 24-5 Complex laceration of the forehead and eyelid. A, Before debridement and closure. B, After

debridement and closure. (From Lawrence PF. *Essentials of Surgical Specialties*. 3rd ed. Philadelphia, PA: Lippincott Williams & Wilkins; 2007.)

Abrasions

Abrasions are injuries in which the superficial skin layer is removed. They may be of variable depth. Abrasions should be gently cleansed of any foreign material. Occasionally, more vigorous rubbing with a scrub brush is appropriate. A local anesthetic can facilitate cleansing. Dirt and gravel are removed to prevent permanent discoloration (traumatic tattooing). The wound must be cleansed within the first day after injury. After this cleansing, an abrasion can be cared for by any method that keeps it clean and moist. The use of topical antibiotic ointment or protective dressings is appropriate.

Contusions

A contusion is an injury that is caused by a forceful blow to the skin and soft tissues. The entire outer layer of skin is intact, although it is injured. Contusions require minimal early care. They should be evaluated early to diagnose a possible deep hematoma or tissue injury. Large or expanding hematomas may require evacuation, particularly if, through pressure, they threaten the viability of the overlying skin, cause vascular or neurologic compromise, or cause airway obstruction.

Avulsions

Avulsions are injuries in which the tissue is torn off, either partially or totally. In partial avulsions, the tissue is elevated but still attached to the body. If this raised portion of the tissue is adequately vascularized and appears viable, it is gently cleansed, irrigated, replaced into its anatomic location, and anchored with a few sutures. If the tissue is not viable but is still attached, the best approach is usually to excise the tissue and use an alternate method of closure (e.g., skin graft, local flap; discussed later). Completely avulsed tissue usually cannot be directly replaced as a graft because it is too thick to permit reliable healing. In some cases, the skin is debulked, defatted, and used as a skin graft.

Major avulsions (e.g., amputation of extremities, fingers, ears, nose, scalp, eyelids) require specialty evaluation and care. Because replantation of some avulsed tissue is possible if it is handled appropriately, a replant team should be consulted promptly. For appropriate tissue preservation techniques, see the discussion of amputations.

Bites

Bites from animals and humans are a major problem because they are heavily contaminated by bacteria. Although dog bites may be appropriately left open for wound care, most, if handled appropriately, can be closed and heal without infection. Because of their much heavier bacterial contamination, however, human bites should be irrigated, debrided, and left open. In sensitive areas such as the face, thorough debridement and attempted closure may be appropriate. Broad-spectrum antibiotics should also be administered. Human bites to the hand are a special topic and are discussed later. Immobilization and elevation of extremity wounds aid in the healing of these heavily contaminated wounds.

Contaminated Wounds

A contaminated wound is one that has been exposed to bacteria from the body or local environment. The management of acute, significantly contaminated wounds consists of debridement, irrigation, and healing by secondary or tertiary intention. The use of antibiotics is reserved for severely contaminated wounds, wounds in immunocompromised patients, contaminated wounds that involve deeper structures (e.g., joints, fractures), and obvious infection. The choice of antibiotic depends on the most likely organisms given the cause of the injury. Broad-spectrum antibiotics with coverage of *Staphylococcus aureus* are usually recommended. Contaminated wounds are closed cautiously, depending on the degree of contamination and the location of the wound. Deep sutures should be kept to a minimum and should be monofilament. Patients with contaminated wounds are reevaluated within 24 to 48 hours. If any signs of deep infection are seen on reevaluation, at least a portion of the wound is opened by removing the sutures.

Contaminated Chronic Wounds

Lacerations and open injuries that are older than 24 hours require debridement and irrigation. With few exceptions, systemic antibiotics are not helpful in controlling bacterial colonization within a contaminated chronic wound. Antibiotic penetration into a chronic wound, with its granulating fibrous bed, is poor and unpredictable. Topical antibiotic cream (e.g., silver sulfadiazine [Silvadene], bacitracin, Neosporin) may be helpful in areas of partial-thickness skin loss. However, some of these topical agents inhibit epithelialization and the initial aspects of wound healing. Highly toxic solutions (e.g., alcohol, hydrogen peroxide) may adversely affect wound healing by destroying normal tissue. Contaminated wounds should be closed only after bacterial contamination is controlled. Chronic wounds that show no evidence of epithelialization or contraction or that are any color but the beefy red of a granulating bed usually have significant bacterial contamination and may be clinically infected. Although the type of organism is important, the principal determinant of wound sepsis seems to be the total bacterial load per gram of tissue ($>10^5$ bacteria/g tissue). Proteinaceous and necrotic debris may also be treated with enzymatic (e.g., collagenase and urea) as well as surgical debridement.

Wound Management

The initial care of the wound is a major determinant in healing. Methodical assessment of the injury, followed by meticulous closure, minimizes deformity and maximizes the functional result. Evaluation includes an assessment of tissue injury, the amount of tissue lost, and the degree of injury to deeper structures. Treatment of a wound begins after the patient is evaluated and stabilized. After careful debridement and hemostasis, the injury pattern and tissue deficit are defined before the appropriate reconstructive technique is selected. Bleeding within the wound is controlled by direct pressure. Random clamping of tissue with hemostats should be avoided because it can crush normal tissue or injure other structures (e.g., nerves). Because a tourniquet can increase venous bleeding or cause limb ischemia, it is used only to control life-threatening hemorrhage that cannot be controlled by other means. After bleeding is controlled, the wound is gently irrigated with a physiologic solution (e.g., normal saline).

After the wound is cleaned, the viability of the wound margins is assessed. Clean lacerations have minimal surrounding tissue injury. Contused, contaminated wounds have a crush component of surrounding ischemic tissue. In general, recent, clean wounds without tissue loss can be gently irrigated and closed. However,

crushed, contaminated wounds have areas of tissue injury and devitalization that may require debridement and closure, delayed closure, or even the use of skin grafts or flaps to resurface injured areas that have inadequate overlying tissue. Specialized tissues (e.g., eyebrows, eyelids, ears, lips) and other tissues that are difficult to replace precisely should be debrided only by a physician experienced in complicated wound care. Some areas of the body (e.g., face) have a rich vascular supply and tend to heal well. However, the viability of portions of these wounds initially may be in question. As a rule, any questionable tissue should be gently irrigated and reexamined 24 to 48 hours later. Although contused, crushed injuries predictably have a less favorable outcome, precise reconstruction can optimize the results.

A recent adjunct to wound management has been a vacuum-assisted closure device (V.A.C., Kinetic Concepts, Inc., San Antonio, TX). This device consists of a sponge that is placed in the wound bed, which is then sealed with a dressing and connected to suction. The ability to prescribe negative pressure wound therapy provides multiple benefits for wound management and closure. The V.A.C. system will assist in the promotion of granulation tissue formation, aid in the removal of interstitial fluid, and uniformly draw wound edges closer together through the use of the controlled, localized negative pressure.

For all penetrating injuries and many nonpenetrating injuries (e.g., abrasions, burns, frostbite), the patient's tetanus immunization status must be determined. Guidelines for wounds that may be tetanus-prone should be followed (Table 24-1).

TABLE 24-1 Immunization Recommendations

History of Immunization	Tetanus Prone		Nontetanus Prone	
	Tetanus Toxoid	Tetanus Immune Globulin	Tetanus Toxoid	Tetanus Immune Globulin
Unknown or incomplete	0.5 mL ^a	Yes	0.5 mL ^a	No
Complete, last booster >5 y ago	0.5 mL	No	No ^b	No
Complete, last booster <5 y ago	No	No	No	No

^aIn unimmunized children, diphtheria, tetanus or diphtheria, pertussis, tetanus is used. Completion of immunizations is necessary.

^bYes, if booster >10 year ago.

RECONSTRUCTION OF LARGE WOUNDS AND TISSUE DEFECTS

Wounds that cannot be repaired by simple approximation of the wound margins often require an alternate method of reconstruction (e.g., graft, flap). When choosing the appropriate method of reconstruction, the concept of a “reconstructive ladder” must be kept in mind (Figure 24-6). This ladder is a classification of the methods of wound reconstruction in order of increasing complexity. Simpler methods are often best, but they do not always suffice. The different “rungs” of the ladder are discussed in this section (direct closure, where appropriate, was discussed previously under “Types of Wounds and Their Treatment”).

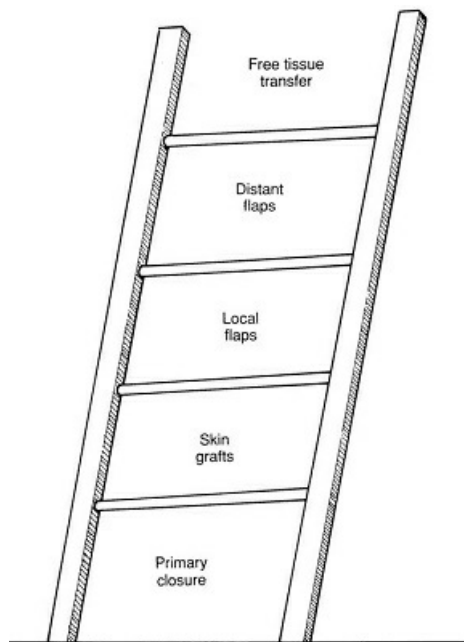

Figure 24-6 The reconstructive ladder. (From Lawrence PF. *Essentials of Surgical Specialties*. 3rd ed. Philadelphia, PA: Lippincott Williams & Wilkins; 2007.)

Skin Grafts

A skin graft is a portion of the skin (including the epidermis and a variable amount of dermis) that is completely removed from its original location (donor site) and transferred to another area of the body (recipient site). No underlying tissue is included. Because of its separation, a skin graft derives all of its nutritional supply from its recipient bed. It carries neither vasculature nor any lymphatic or nerve structures. Skin grafts are categorized according to species and thickness.

Species Classification

An autograft is a graft taken from one place on an individual and transplanted to another place on the same individual. Immunologic compatibility is ensured, and the graft is considered permanent. An **allograft** (homograft) is a graft taken from one individual (usually a cadaver) and transplanted to another individual of the same species. These grafts are useful for temporarily resurfacing defects. Rejection eventually occurs, except in cases of transplantation between identical twins or, potentially, in people who are permanently immunosuppressed. The third type of species graft, a xenograft (heterograft), is a graft from a donor of one species to a recipient of a different species. This type of graft, commonly used in clinical practice, entails the use of porcine skin to cover large skin and soft tissue defects on a temporary basis.

Recently, various types of dermal substitutes have been developed and widely used for wound care and soft tissue reconstruction. One such dermal substitute product, acellular dermal matrix (ADM), is different from classical allografts or xenografts in that it is prepared by decellularizing donor dermis and leaving only extracellular matrix components. Alloderm (LifeCell, Branchburg, NJ) is a type of ADM made from human cadaver dermis. Thus, Alloderm promotes revascularization and dermal regeneration. It was initially used in burn reconstruction but is now also used for other large soft tissue defect reconstructions as well as chest and abdominal wall repair. Other commercially available allogeneic ADM products are DermaMatrix (MTF,

Edison, NJ), FlexHD (MTF, Edison, NJ), GraftJacket (Wright Medical Technology, Arlington, TN), DermACELL (Arthrex, Naples, FL), Repriza (Specialty Surgical Products, Victor, MT), DermaSpan (Biomet, Warsaw, IN), and AlloMax (CR Bard, Warwick, RI). Xenogeneic ADM, on the contrary, is created by using porcine or bovine dermal sources, which require extra processing to reduce immunogenicity. The examples of xenogeneic ADM include Surgisis Biodesign (Cook Surgical, Bloomington, IN), Oasis (Cook Biotech, Lafayette, IN), Tutopatch (RTI Biologics, Alachua, FL), and Strattice (LifeCell, Branchburg, NJ). Some skin substitutes are available as a bilayer form in which one layer emulates epidermis, whereas the other layer functions as dermis. For example, Integra (Integra LifeSciences, Plainsboro, NJ), widely used for various types of wounds, consists of a porous layer of bovine collagen and glycosaminoglycan (GAG) matrix attached to a silicone membrane layer. The collagen–GAG matrix serves as a dermal replacement, whereas the silicone layer provides a barrier against moisture loss. In contrast to acellular dermal substitutes, cellular dermal matrix contains living fibroblasts. Apligraf (Organogenesis, Canton, MA), a type of cellular dermal matrix, was initially approved by the Food and Drug Administration (FDA) for the treatment of venous ulcers that have failed to heal with conventional wound care. It is created by culturing fibroblasts derived from neonatal foreskin in a bovine type I collagen matrix. Although the long-term stability of these skin substitutes is less than that of autografts, they can play a significant role in early wound coverage.

Thickness Classification

A **split-thickness skin graft** includes the epidermis and a portion of the dermis (Figure 24-7). The graft includes a variable number of dermal appendages, depending on the thickness of the dermis taken with the graft. The success of the skin graft increases with thinner grafts because less vascular ingrowth is required to maintain their viability. Thinner grafts can also be expanded to a greater degree than thicker grafts. They are used in areas of large skin loss (Figure 24-8), over areas of granulating tissue, and in areas of marginal vascularity or potential contamination. These grafts are harvested with an air- or electric-powered dermatome or a specialized freehand knife. The donor site, which represents a partial-thickness loss, heals by re-epithelialization from wound edges and from residual deeper skin dermal appendages scattered throughout the wound base. The donor site requires ongoing care to prevent secondary infection, which can create full-thickness loss. This care consists of keeping the wound moist while minimizing contamination, pressure, and desiccation. Split-thickness skin grafts are usually taken from the buttock or high thigh area because of the large amount of surface area available and the relatively inconspicuous location. Split-thickness skin grafts have an added benefit in that they can easily be “meshed” with an operative device at various ratios (e.g., 2:1, 3:1, 4:1). This allows for gentle separation of the meshed tissue for greater surface area coverage.

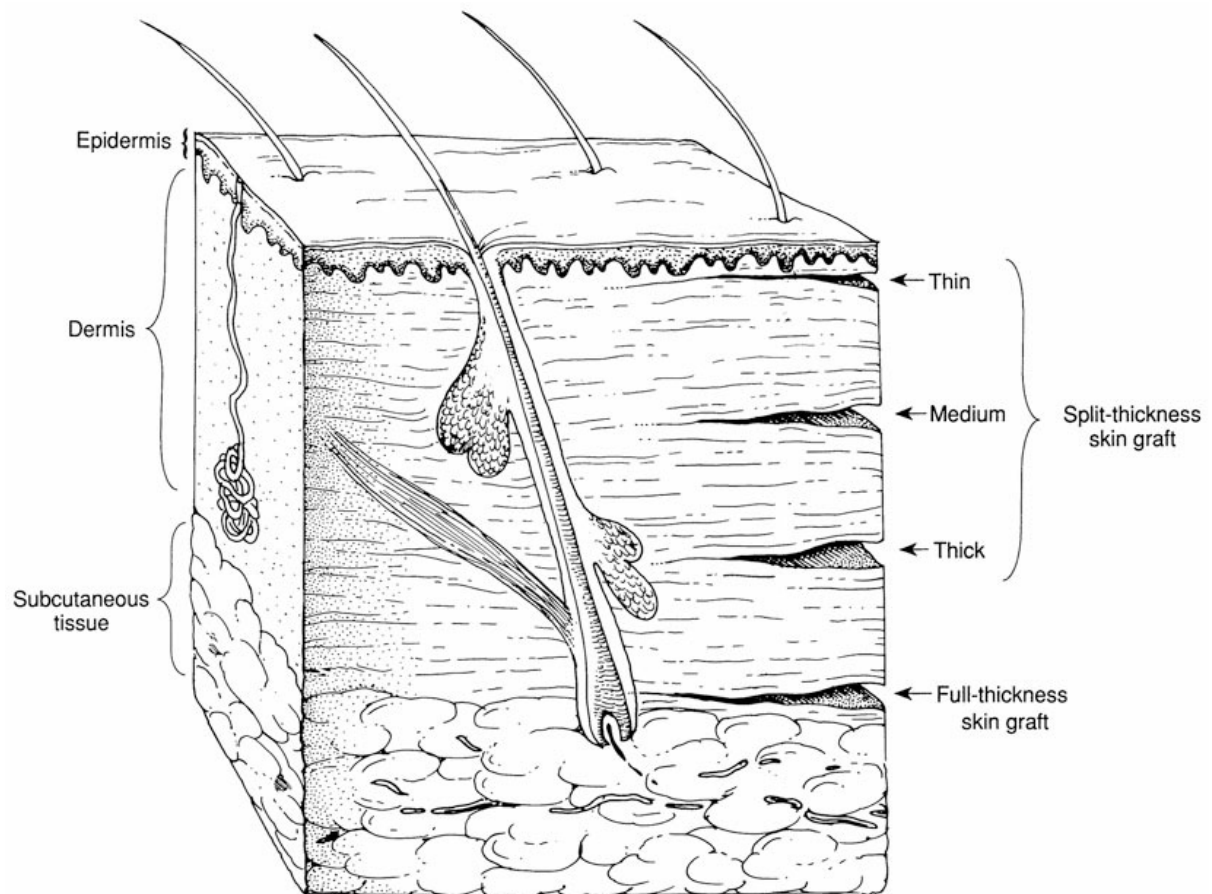

Figure 24-7 Different levels of thickness of skin grafts. (From Lawrence PF. *Essentials of Surgical Specialties*. 3rd ed. Philadelphia, PA: Lippincott Williams & Wilkins; 2007.)



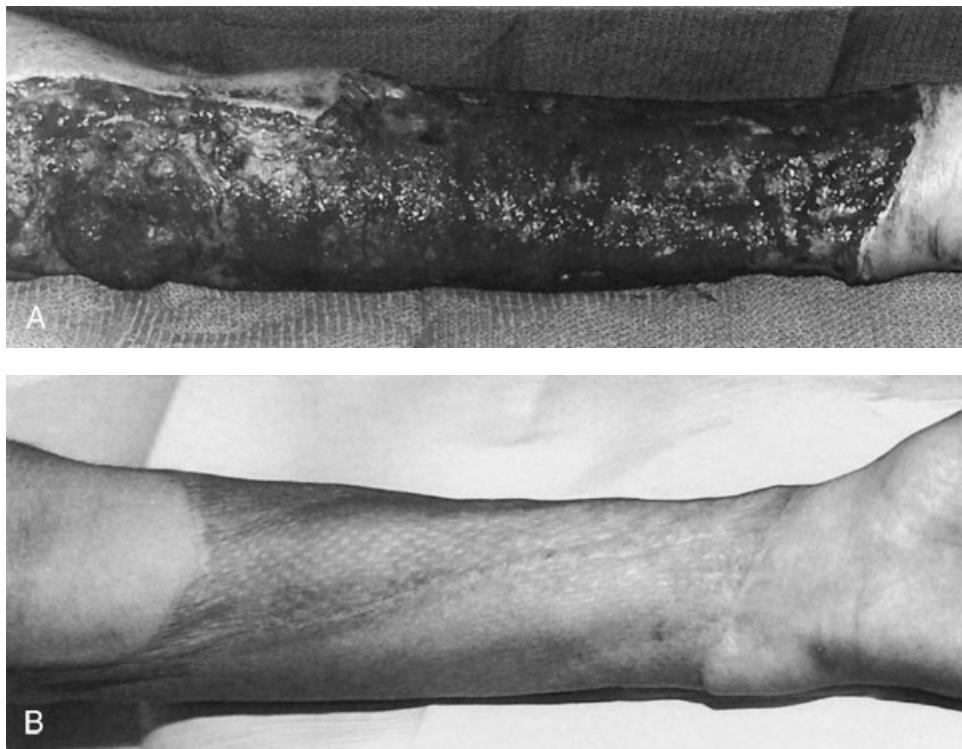

Figure 24-8 Open wound of the forearm. A, Before split-thickness skin grafting. B, After successful healing of a meshed graft. (From Lawrence PF. *Essentials of Surgical Specialties*. 3rd ed. Philadelphia, PA: Lippincott Williams & Wilkins; 2007.)

A **full-thickness skin graft** consists of the epidermal layer and the entire thickness of the dermis (see Figure 24-7). In contrast to a split-thickness graft, it provides a more durable form of coverage, its appearance is more normal, and it carries an increased number of dermal appendages. However, because of its greater thickness and slower revascularization, it may be less likely to succeed than a split-thickness skin graft. The absolute thickness may vary according to the thickness of the dermis at the donor site. A thin full-thickness skin graft may be obtained from the eyelid or postauricular areas. Thicker full-thickness skin grafts can be obtained from the cervical and groin areas. Full-thickness grafts are usually used on the face because of their better color match, on the fingers to avoid joint contractures, and at any site where thicker skin or less secondary contraction is desired. Because the donor site is a full-thickness defect, it is managed by either primary closure or split-thickness skin grafting. This factor limits the size of full-thickness skin grafts. These grafts are usually taken from the groin, postauricular area, upper eyelid, supraclavicular area, or scalp. The last four locations are useful for reconstruction in the head and neck because of proper color match, but a limited amount of skin is available (Figure 24-9).

Split-thickness graft	Full-thickness graft
Success higher (more reliable)	Success lower
Less 1st degree contraction	Greater 1st degree contraction
Greater 2nd degree contraction	Less 2nd degree contraction
Donor site heals by reepithelialization	Donor site must be closed
May be used in most wounds	Used in specialized situations

Figure 24-9 Comparison of split-thickness and full-thickness skin grafts. (From Lawrence PF. *Essentials of Surgical Specialties*. 3rd ed. Philadelphia, PA: Lippincott Williams & Wilkins; 2007.)

When a graft is harvested, it contracts immediately after it is freed from the surrounding tissue. This primary skin graft contraction is related to the number of elastin fibers in the graft. Thus, the thicker the graft (because of the greater number of elastin fibers it contains), the greater the primary contraction.

Secondary contraction occurs during the healing phase (Figure 24-9). As healing occurs, the graft contracts to leave a smaller surface area. The thicker the graft, the less secondary contraction occurs. This phenomenon is more closely related to the percentage of dermis in the graft than to the actual thickness. Consequently, a graft that includes 50% of the dermis would be predicted to contract less than a graft that contains 30%. Secondary contraction is mediated by myofibroblasts (specialized fibroblast-like cells that contain smooth muscle contractile elements) within the wound. The dermis suppresses the myofibroblast population. Greater suppression is seen with greater thickness of the dermis.

Contraction must be taken into account when planning reconstruction. Thus, reconstruction of defects or

scar contractures may need more graft placed than initially predicted. On the contrary, secondary graft contraction may be used to provide an advantage. A large defect can be surfaced with a thin split-thickness skin graft with the expectation that the total surface area will shrink with the skin graft contraction. A secondary procedure can be performed to excise a portion of the defect and leave a much smaller defect.

Skin Graft Healing

Because the skin graft is completely isolated from its original nutrient source when it is harvested, it must survive initially by diffusion of oxygen and nutrients from the recipient bed. The diffusion of nutritional elements and fluid from the recipient site and the subsequent diffusion back to the host bed of metabolic waste products is called “plasmatic imbibition.” This process allows the skin graft to survive for the first 48 to 72 hours after placement. Vascular ingrowth begins shortly after the skin graft is placed on the host bed. However, adequate nutritional exchange to maintain tissue viability does not occur until 48 to 72 hours after graft placement. The new ingrowth of capillary tissue into the graft (neovascularization) is known as “inosculation.” The recipient bed is prepared by minimizing the bacterial concentration and removing poorly vascularized tissue. Wounds may require debridement at grafting or even several days before grafting. An adequate vascular supply must be ensured, particularly in the compromised extremity. Physical examination is usually sufficient, but Doppler examination or arteriography may be necessary. If local blood flow is inadequate, vascular bypass or another procedure may be necessary. A well-vascularized recipient site, if kept clean, shows signs of local capillary proliferation. The mixture of capillary buds and connective tissue (granulation tissue) is usually beefy red and bleeds easily to touch. In most cases, it forms a good recipient bed for skin grafting, but because it is a chronic open wound, it also supports bacterial growth.

The graft should be immobilized on the recipient site to prevent shear forces from dislodging the tenuous ingrowth of new capillaries. Separation of the graft from its bed prevents both the diffusion of nutrients and the ingrowth of new vascular tissue, resulting in the loss of the skin graft. Because skin grafts require a well-vascularized recipient bed, they do not take on relatively avascular structures (e.g., bone, tendon, heavily irradiated areas, infected wounds). However, skin grafts take well on periosteum, peritenon, and perichondrium.

Graft failure is usually caused by a mechanical blockage of diffusion (e.g., hematoma or seroma under the graft), shearing forces that dislodge the graft from its recipient bed, or an inadequate recipient site (because of contamination or poor blood supply). Systemic factors (e.g., malnutrition, sepsis, medications) may also play a role in the success of the skin graft. Systemic steroids, antineoplastic agents, and vasoconstrictors (e.g., nicotine) may adversely affect skin graft survival and wound healing in general.

Flaps

Tissues that are transferred from one location to another and are supported by an intact blood supply are commonly known as “flaps.” They are typically used to replace tissue that is lost because of trauma or surgical excision. Flaps provide temporary or permanent skin coverage in critical areas that require good soft tissue bulk for underlying structures (e.g., tendons, joints). They may also provide increased padding over bony prominences (e.g., pressure sore reconstruction). They bring a better blood supply to relatively poorly vascularized areas and are occasionally used to improve sensation to an area by bringing in an accompanying

nerve supply. In addition, they are used to carry specialized reconstructive tissue (e.g., bone, cartilage). Flaps may consist of skin, subcutaneous tissue, muscle, bone, cartilage, nerve, and such specialized tissues as jejunum, omentum, or fascia. Skin flaps are classified according to their vascular anatomy as random or axial and according to their anatomic location as local, regional, or distant.

A **random-pattern skin flap** is an area of skin and subcutaneous tissue that has no specifically defined vascular distribution (Figure 24-10). For viability, the flap depends mostly on the random dermal and subdermal plexus of vascular structures. It has a limited length-to-width ratio to ensure that enough blood vessels are included to provide nutrition throughout its length. Random flaps may be raised in any location, assuming normal vascularity of the skin.





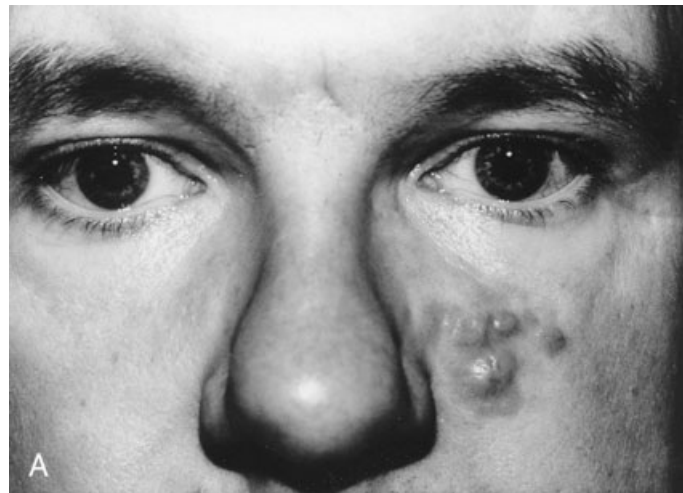

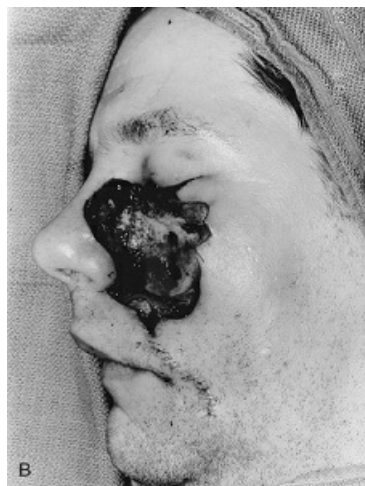

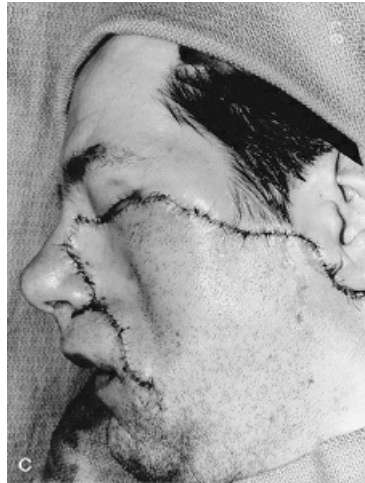

Figure 24-10 A, Patient with a dermatofibrosarcoma protuberans of the left lower eyelid and cheek. B, After radical resection. C, After coverage with a random-pattern skin flap of adjacent cheek and neck skin. The length-to-width ratio of the flap is approximately 1:1. (From Lawrence PF. *Essentials of Surgical Specialties*. 3rd ed. Philadelphia, PA: Lippincott Williams & Wilkins; 2007.)

A **Z-plasty** is a specific use of random-pattern skin flaps. It involves raising two random flaps in a Z-shape. The flaps are interpolated and then interdigitated with one another (Figure 24-11). In so doing, two things are accomplished. First, the scar is lengthened at the expense of width. Second, the direction of the scar is reoriented. Z-plasties are often used when scar contractures have developed. Varying the angle of the Z will vary the amount of lengthening of the skin. The normal angles are usually 60 and 120 degrees.

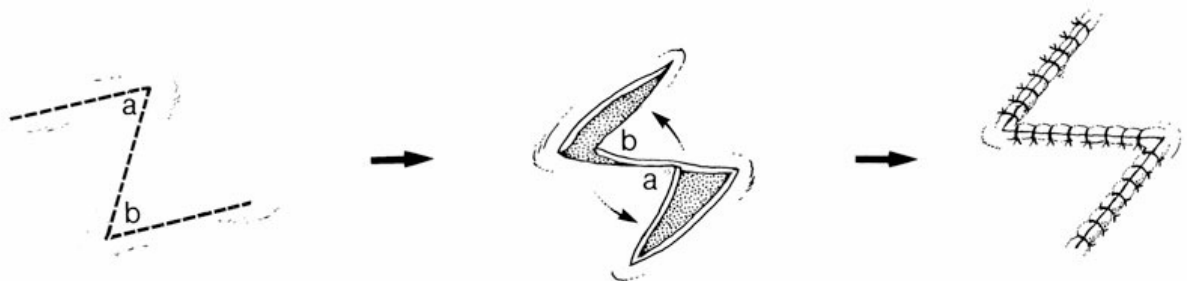

Figure 24-11 A Z-plasty is used to reorient and lengthen a scar (distance *a* to *b*) at the expense of width. (From Lawrence PF. *Essentials of Surgical Specialties*. 3rd ed. Philadelphia, PA: Lippincott Williams & Wilkins; 2007.)

Axial-pattern, or arterialized, flaps differ from random-pattern flaps because they are based on a named blood supply (Figure 24-12). The underlying vasculature must be well mapped, and the flap outline must be designed to maximize the vascular supply. The vascular supply must include a direct artery and accompanying veins. Specific axial-pattern skin flaps in different anatomic locations take advantage of known cutaneous arteries. Because of this known arterial supply, a greater length-to-width ratio (up to 5:1 or 6:1) is usually possible than with the random flap. Some axial flaps may be used as free flaps (see later discussion).





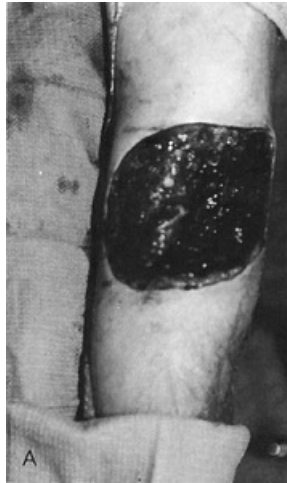

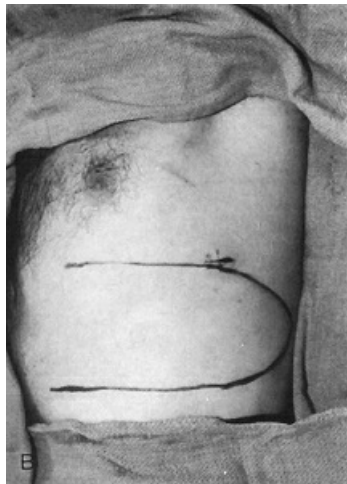

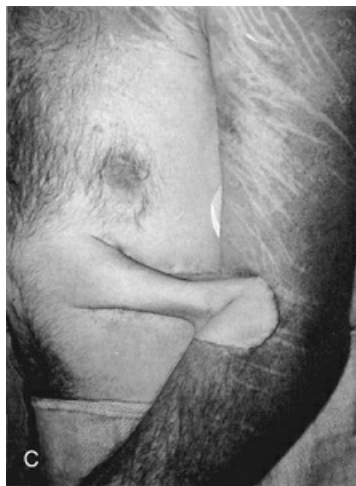

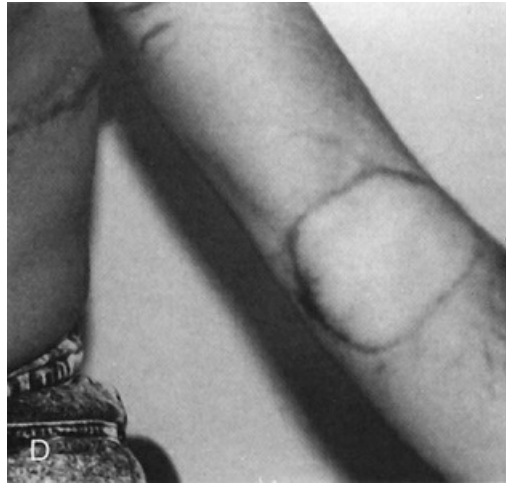

Figure 24-12 A, Open wound of the antecubital fossa. B, A thoracoepigastric axial-pattern skin flap is designed. Its length greatly exceeds its width. C, The flap is attached as a pedicled flap and left for several weeks before the pedicle is divided. D, After the pedicle is divided, is inset, and has healed. (From Lawrence PF. *Essentials of Surgical Specialties*. 3rd ed. Philadelphia, PA: Lippincott Williams & Wilkins; 2007.)

Tissue expansion is a comparatively new technique that uses the ability of the skin to relax and expand as a result of tension applied to it. When local tissue directly adjacent to the wound is the best option for reconstruction (e.g., scalp defects), the two-stage process of tissue expansion is used. An inflatable prosthesis is placed beneath the skin or other tissue to be expanded. After initial healing occurs, the expander is serially inflated through a valve or injection port, usually weekly. When full expansion is achieved, the expander is removed at a second operation. The expanded tissue is used as a local flap to reconstruct the wound (Figure 24-13).



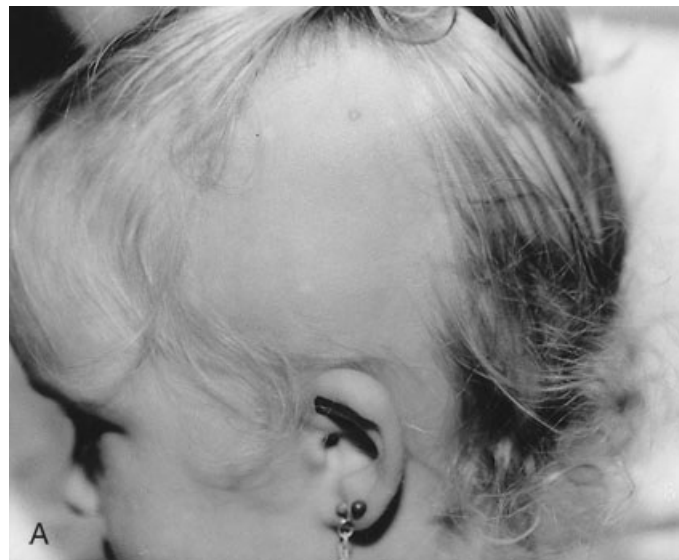

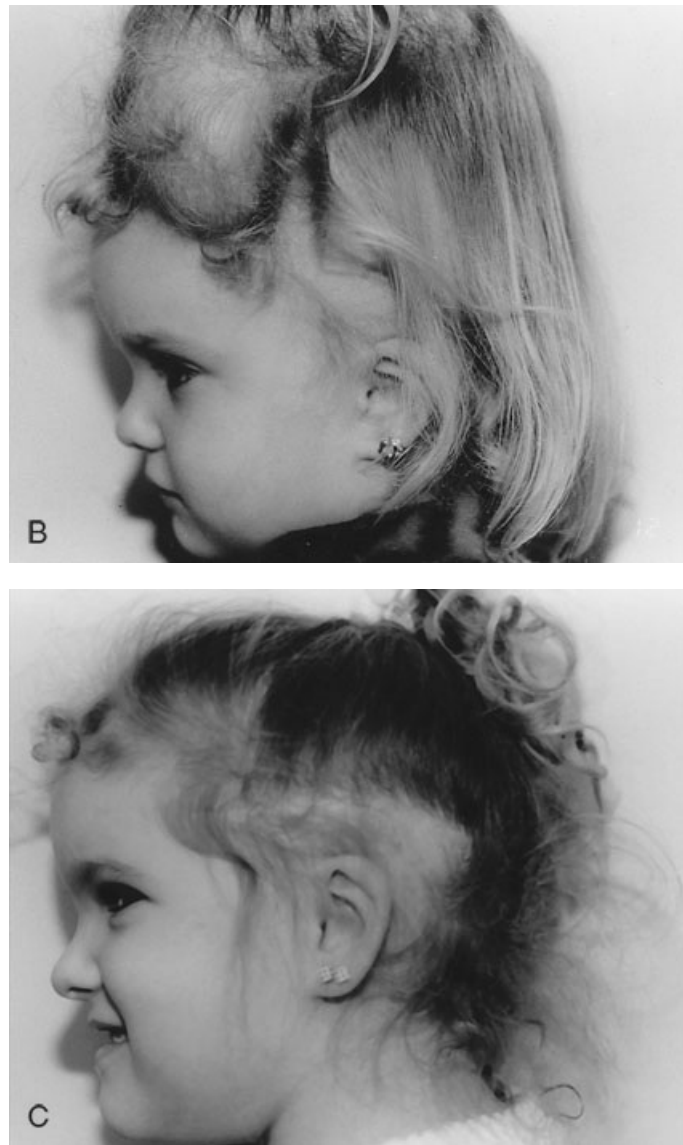

Figure 24-13 A, A young patient with a large sebaceous nevus of the scalp. B, A tissue expander is placed anteriorly and fully inflated. C, Result after resection of the lesion and coverage with the expanded scalp skin. (From Lawrence PF. *Essentials of Surgical Specialties*. 3rd ed. Philadelphia, PA: Lippincott Williams & Wilkins; 2007.)

Composite Flaps

Composite flaps offer another technique for reconstruction. In this technique, multiple tissue types such as skin, fascia, and bone are transferred to allow closure of critical defects with materials similar to those that were lost.

Myocutaneous flaps are the next most complex type of flaps used for reconstruction (Figure 24-14). The skin overlying many muscles of the body is supported by vessels that course directly from the muscle to the skin (musculocutaneous perforators). Large amounts of skin left attached to the underlying muscle can be transferred from one location to another as long as the blood supply to the underlying muscle is preserved. Knowledge of the blood supply to these muscles allows rotation or transposition of the tissue from the donor site to the reconstructed wound. The location of the dominant vasculature is used as the pivot point for the arc

of rotation. In some cases, a muscle alone is transferred and subsequent skin grafting is performed.



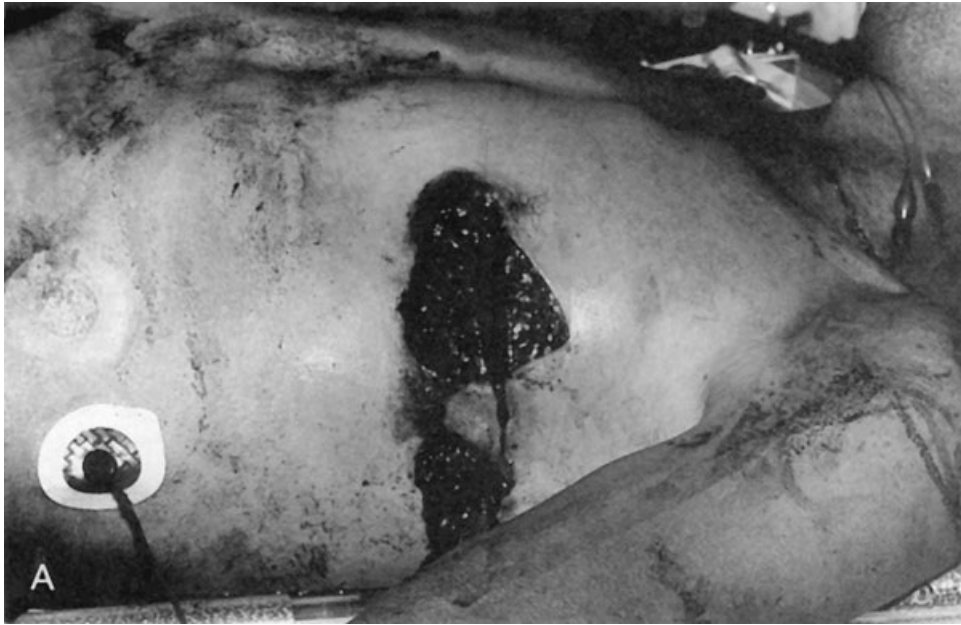

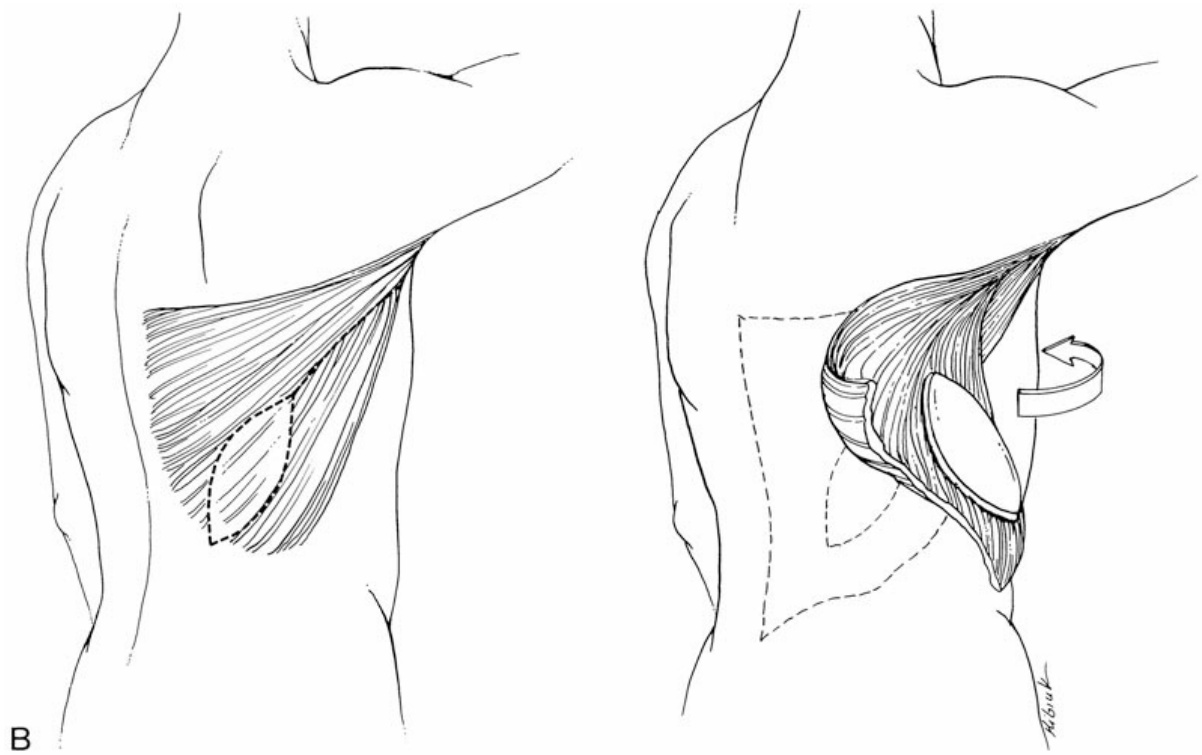

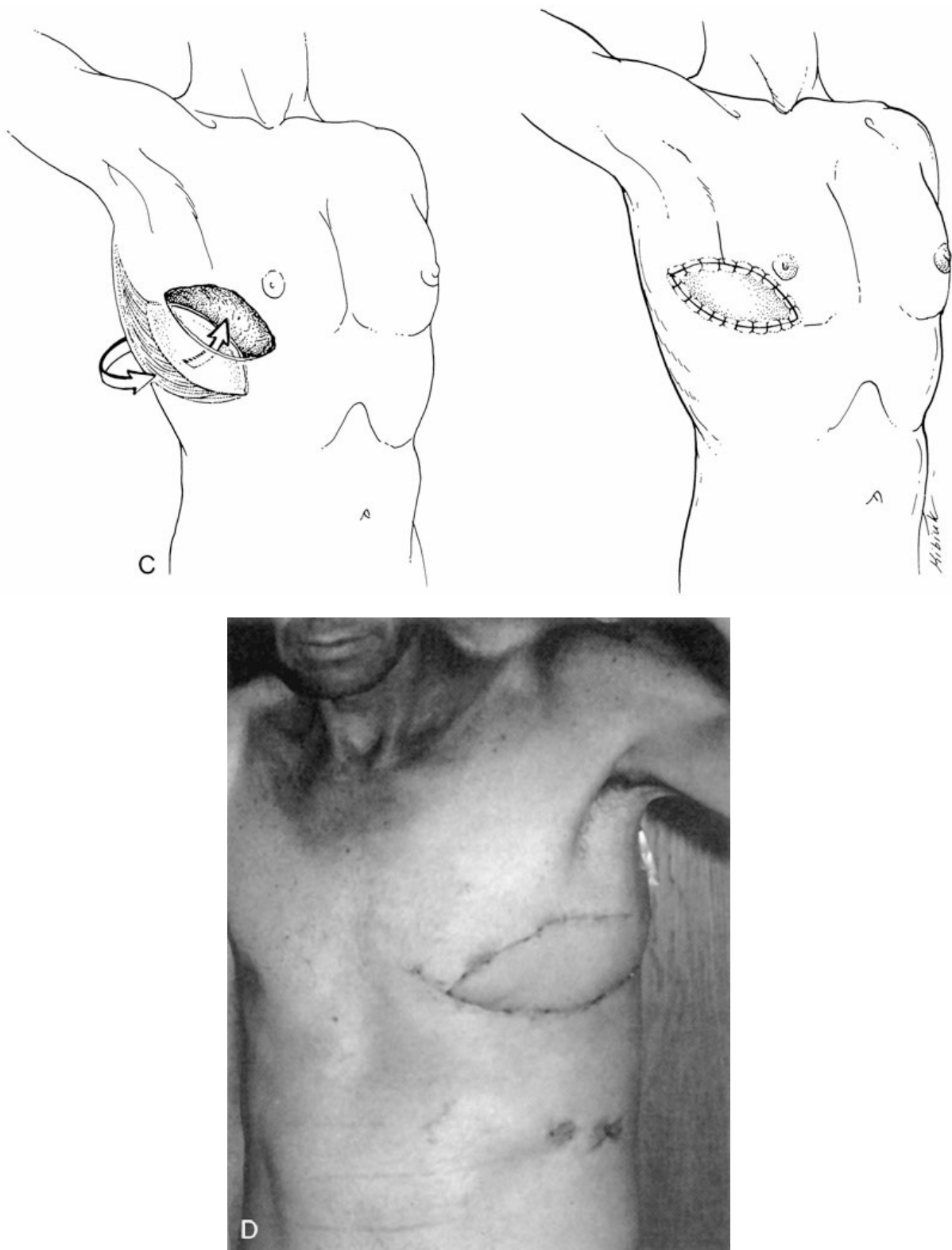

Figure 24-14 A, A patient who had a point-blank shotgun blast to the chest. B, The defect is closed with a latissimus dorsi myocutaneous flap. C, Once the flap is elevated, it is tunneled into the defect on the chest. D, The patient after successful reconstruction. (From Lawrence PF. *Essentials of Surgical Specialties*. 3rd ed. Philadelphia, PA: Lippincott Williams & Wilkins; 2007.)

Fasciocutaneous flaps can also be used for coverage. These flaps are similar to myocutaneous flaps, except

that the blood supply to the skin does not course through muscle. Consequently, these flaps provide thin and well-vascularized coverage from a named artery to assist in covering defects.

Vascularized composite allotransplant is a continuously evolving technique with significant potential for complex wound care. It comprises the transplantation of a vascularized human body part that includes different tissue types such as skin, muscle, cartilage, bone, nerves, lymph nodes, and blood vessels. With this technique, body parts like the hand, abdominal wall, larynx, trachea, penis, and knee have been transplanted. The first face transplantation on a living human using a vascularized composite flap was carried out in 2005 in France.

Flaps Used in Microvascular Surgery

Free flaps raised from a distant site may be used if local skin flaps or regional myocutaneous flaps are not available for wound reconstruction. These flaps are transplanted from one site of the body to another by isolating the dominant artery and veins to a flap and performing a microscopic anastomosis between these and the vessels in or near the recipient wound. Muscle and skin are most commonly used, although bone, nerves, tendons, jejunum, and omentum may also be transferred. Although these flaps may be used in almost any reconstruction situation, they are predominantly used in lower extremity, breast, and head and neck reconstructions (Figure 24-15).

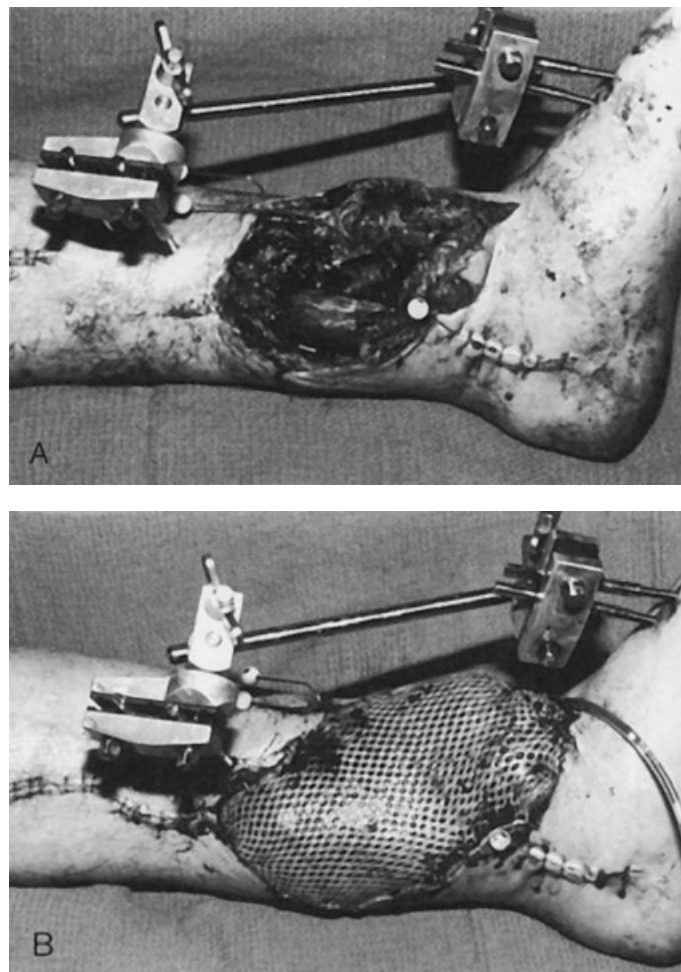

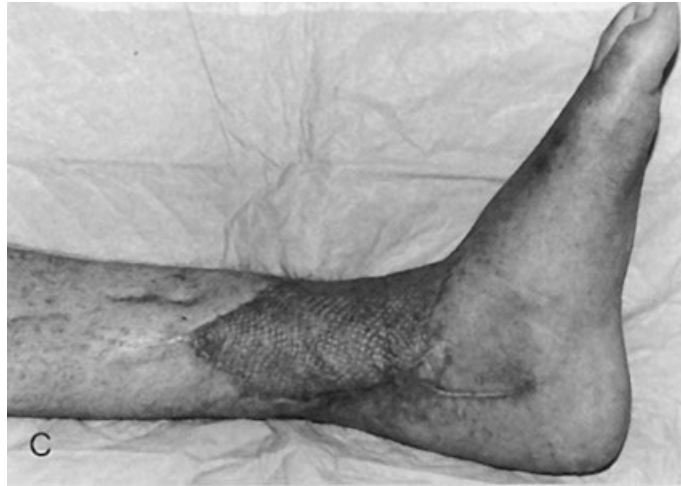

Figure 24-15 A, A close-range shotgun blast to the ankle required external fixation of the ankle and vascular reconstruction. B, The ankle immediately after reconstruction with a free muscle flap and a skin graft. C, Long-term result showing satisfactory reconstruction. (From Lawrence PF. *Essentials of Surgical Specialties*. 3rd ed. Philadelphia, PA: Lippincott Williams & Wilkins; 2007.)

MANAGEMENT OF BENIGN SKIN LESIONS

Types of Lesions

Skin lesions are either benign or malignant. Differentiation is important in providing appropriate care. Common benign lesions include the **nevus**, keratosis, verruca, fibroma, and **hemangioma and vascular malformation**. Common malignant lesions include basal cell carcinoma, squamous cell carcinoma, and malignant melanoma. (See Chapter 22.)

The nevus is the most common lesion in the adult. It is usually brown and slightly raised, and it may have hair (Figure 24-16). Nevi are subclassified according to the appearance and depth of active proliferating cells. Dysplastic nevi have the potential for malignant transformation. They have irregular borders and varying shades of pigmentation. It is impractical to excise all nevi, but suspicious pigmented lesions that have had a recent change in size, elevation, color (brown to black or gray), or irregular borders (notching) should be excised. In addition, lesions that have a surface discharge, a tingling sensation, bleeding, or itching and those that are constantly irritated (e.g., those under a belt line or bra) should be excised. All significant nevi should be carefully observed.

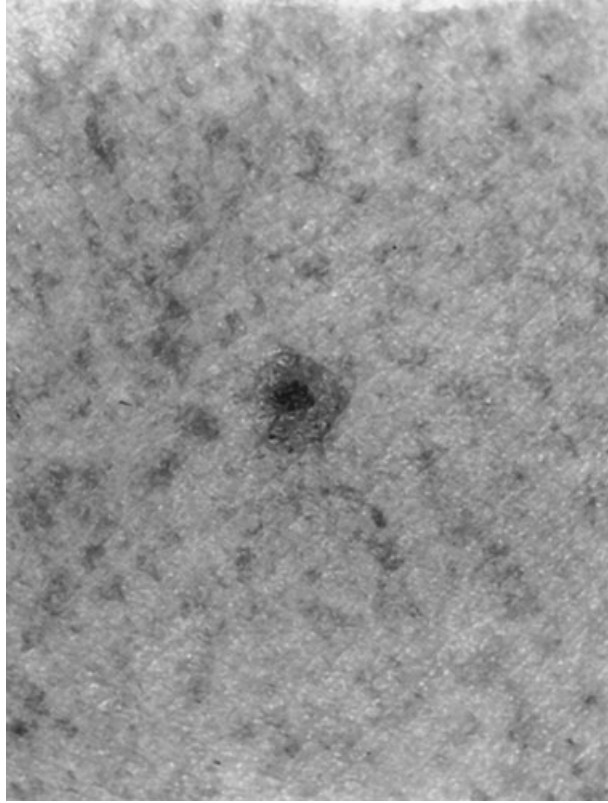

Figure 24-16 Benign nevus. (From Lawrence PF. *Essentials of Surgical Specialties*. 3rd ed. Philadelphia, PA: Lippincott Williams & Wilkins; 2007.)

The second most common type of benign lesion is keratosis. It is subclassified into seborrheic keratoses, actinic keratoses, and **keratoacanthomas**. A seborrheic keratosis is elevated, brown, and has a greasy feeling. It usually has a “stuck-on” appearance and can be treated by freezing, scraping, cauterizing, or excision. If the diagnosis is uncertain, it should be excised. An actinic keratosis is a rough, irregularly shaped, brownish patch, most commonly seen in the elderly. Because these keratoses may be premalignant, some may be removed at the discretion of the surgeon and patient. A keratoacanthoma is a rapidly growing, elevated lesion that may have a central crater or ulceration (Figure 24-17). It usually resolves spontaneously in 4 to 6 months; however, concern over its growth and appearance often justifies excision for diagnosis.



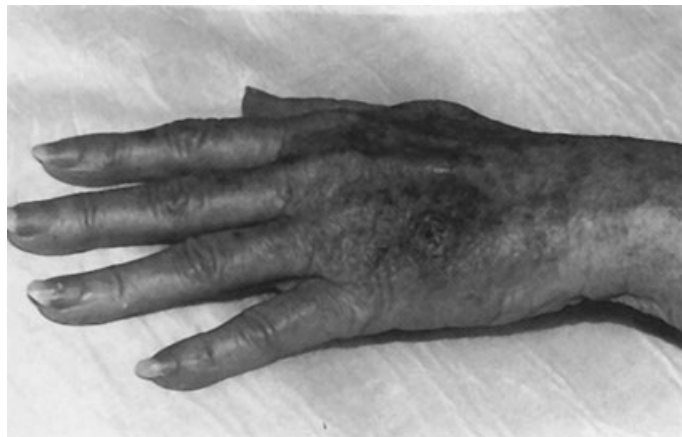

Figure 24-17 Keratoacanthoma of the hand, with a central crater or ulcer. (From Lawrence PF. *Essentials of*

Surgical Specialties. 3rd ed. Philadelphia, PA: Lippincott Williams & Wilkins; 2007.)

A verruca (wart) usually has a viral etiology. It is characteristically self-limiting. Spontaneous disappearance after several years is the rule. Surgical excision is occasionally indicated, especially if the lesion occurs on pressure points and is symptomatic (e.g., soles of feet, palms of hands). However, these lesions are usually removed with cryosurgery or laser vaporization. Persistently enlarging lesions may suggest verrucous carcinoma, a type of squamous cell carcinoma, and require surgical excision.

Fibromas are solid lesions. They occur just below the skin surface and may involve skin structures. They are subclassified into fibromas, neurofibromas, and dermatofibromas. Large or symptomatic fibromas should be removed.

Hemangioma is the most common benign tumor of infancy. It consists of an abnormal collection of blood vessels. Several classifications exist on the basis of the likelihood of proliferation or regression. Hemangiomas tend to involute more than 90% by 9 years of age. Therefore, they are often managed conservatively. However, either medical or surgical treatment is required if proliferation of the lesion causes functional impairment or significant disfigurements. Propranolol, a nonselective β -blocker, induces involution of infantile hemangiomas and is now considered first-line medical treatment for problematic lesions. Steroids, either oral or intralesional, can also prevent further growth of the hemangioma. Pulsed dye and Nd:YAG lasers can also be utilized for both proliferating and residual vessels from hemangiomas. Surgical excision is often delayed until school age and when the child starts to experience psychological distress because of the hemangioma. Surgery can be urgently performed when the lesion is causing visual, airway, or auditory canal obstruction.

Vascular malformations are the other classification of pigmented congenital lesions. They are classified into capillary, lymphatic, venous, and arteriovenous malformations. They present at birth and tend to grow with the child, with no regression being seen. A variety of options exists for these lesions, including laser therapy, embolization, and surgical excision.

Techniques for Excision

In excising small skin lesions or subcutaneous lesions, the goal is to completely remove the lesion while leaving as inconspicuous a scar as possible. Although the surgical technique significantly affects the final appearance of the scar, other factors (e.g., location, size, and orientation of the lesion; overall health; age) also influence the result. A spindle-shaped, or lenticular, incision is made. The total length of the spindle is approximately twice the diameter of the lesion. The long axis of the incision should parallel lines of relaxed skin tension. The incision is made distinctly into the subcutaneous tissue, but should not penetrate into the fascia or deeper structures. Gentle undermining can help reduce tension on the closure. Careful layered closure provides the best result. The specimen should always be sent to the pathologist, even when it appears to be benign.

FACIAL TRAUMA

The patient with facial injuries requires early wound care; accurate diagnosis by history, physical examination, and radiographic studies; and appropriate wound repair and fracture stabilization. Facial fractures should be reduced and stabilized within the first 5 to 7 days. If the patient's condition allows it and evaluation of the facial injuries is complete, early repair is preferable.

If the patient has other significant injuries (e.g., closed head, intrathoracic, cervical spine, or intra-abdominal injuries), medical attention to these injuries takes priority over repair of the facial fractures. However, fixation of a facial fracture can be combined with neurosurgical, orthopedic, or other procedures without increased morbidity. This approach allows early or immediate repair of the facial injuries, diminishing the effects of soft tissue contraction, potential infection, and scarring. Secondary revision of facial injuries may be required but should be delayed until scars mature and fractures heal (6 to 12 months). Occasionally, skin grafts and flaps are required for large soft tissue defects.

Emergency Care

The initial care of the patient with facial injuries focuses on managing the airway, immobilizing the cervical spine, and controlling bleeding. Foreign material and blood are removed from the airway either by hand or by suction. Tracheostomy is seldom indicated when the injury involves only the facial soft tissues. However, for facial fractures, bleeding, and potential cervical spine injuries, cricothyroidotomy or early tracheostomy may be appropriate. After the airway is clear and adequate ventilation is established, bleeding should be controlled. Direct pressure is usually adequate. Dressings wrapped around the face rarely ensure prolonged control of bleeding. Vessels should not be clamped until the injury is adequately visualized because blind clamping can injure important structures (e.g., facial nerve).

After the extent of injury is assessed, the wound is carefully cleansed. All foreign material should be carefully removed. The wound is also palpated or gently explored to detect underlying injury to bony structures. Manual physical examination is the most sensitive means of detecting facial fractures. After initial wound care and hemostasis, the underlying structures can be repaired.

Soft Tissue Defects

As soon as the patient's general condition allows, soft tissue injuries are treated. Ideally, treatment occurs within the first several hours after injury. If the patient's general condition is not good, primary wound closure may be delayed. Because of the excellent vascular supply of the face, facial wounds can be closed up to 24 hours after injury if necessary. Soft tissue repair of the face requires gentle cleansing, minimal debridement, and restoration of all available parts. Most injuries cause little or no tissue loss once they are evaluated. The illusion of skin loss is the result of skin elasticity and retraction. Although nonviable tissue should be removed, questionable areas of skin should be replaced gently.

Early, skillful repair of soft tissue injuries provides the best result. Local anesthetics that contain epinephrine are used to allow adequate wound cleansing and hemostasis. After the wound is irrigated and debrided, it is carefully closed. The possibility of injury to deeper structures (e.g., facial nerve, lacrimal apparatus, parotid duct) is considered next (Figure 24-18). Although a rapid assessment of facial nerve function is possible in the awake, cooperative patient, it can be extremely difficult in the multiply injured or comatose patient. Ideally, facial nerve injuries should be identified on initial physical examination, so that repair may be planned. Parotid duct injuries should be suspected when a cheek laceration crosses a line from the tragus of the ear to the base of the nose.

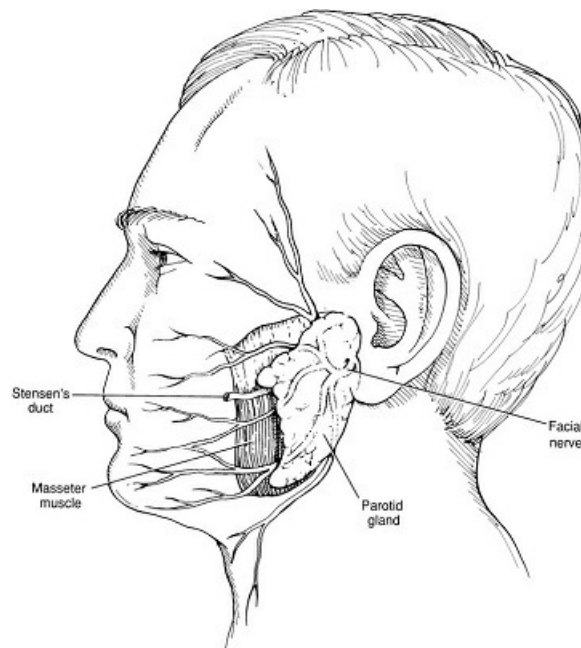

Figure 24-18 Anatomy of the parotid gland showing Stensen's duct and the relation of the facial nerve to the parotid gland and the face. (From Lawrence PF. *Essentials of Surgical Specialties*. 3rd ed. Philadelphia, PA: Lippincott Williams & Wilkins; 2007.)

Injuries around the eyelids should be carefully evaluated because of the precision of repair required and the possibility of injury to the lacrimal apparatus. Debridement must be conservative in areas such as the eyebrows, eyelids, nose, ears, and lips. Because these areas are extremely difficult to reconstruct, it is better to repair questionably ischemic areas, even if a minor revision is required later, than to sacrifice large portions of usable tissue. However, obviously nonviable tissue must be debrided.

Treatment of specific injuries (e.g., abrasions, lacerations) is similar to that in other parts of the body. Lacerations around the lip and other such areas require independent reconstruction of the muscle layers. For most injuries, topical antibiotic ointments are adequate to keep the wound clean and moist. Their antimicrobial component has minimal effect. Systemic antibiotics are not routinely required in facial injuries unless there is massive gross contamination or open injury to deeper structures (e.g., cartilage, bone). Tetanus prophylaxis should always be considered. Sutures are left in place for 5 to 6 days. In significantly contused and crushed tissue, sutures may be left a few days longer. Although the initial injury and the patient's genetic makeup are the main determinants in the outcome of healing, appropriate initial handling of the wound is also an important factor.

Simple lacerations are appropriately repaired by a generalist who uses careful technique. More complex injuries that involve stellate lacerations, crush injuries, or devitalized or avulsed tissue should be referred to a specialist. Likewise, significant injuries to the eyelids and injuries that involve deeper structures (e.g., nerve injury, parotid duct injury, fractures) require prompt referral.

Facial Fractures

General Principles

Facial fractures are common in patients who have traumatic injuries. Common causes include motor vehicle

accidents, assaults, falls, and athletic injuries. These fractures may be open or closed. The overlying tissue may be significantly injured or contused in closed injuries. A history of the injury often indicates the facial area involved. The nasal bone and the zygomatic–malar area are the most commonly injured areas, followed by the mandible and the maxilla. Many patients have multiple facial fractures.

Most facial fractures can be diagnosed on the basis of physical examination, which should include gentle examination and palpation of the facial bones. A fracture is suspected if there is any mobility of facial bones, asymmetry, palpable bony step-offs, extraocular muscle irregularities, sensory loss, localized pain or tenderness, or malocclusion of the teeth. This examination should be followed by radiographic evaluation after the cervical spine is cleared. Of patients with significant facial injuries, 15% to 25% have concomitant cervical spine injuries. The possibility of skull fracture and intracranial injury is also evaluated.

X-ray evaluation consists of a complete facial bone series, which includes the Water's, anterior–posterior, Caldwell, and lateral views. When computed tomographic (CT) scan is not available or the index of suspicion for any bony injury is low, these plain radiographs can be used as screening examination.

The Water's view, an oblique anterior–posterior projection or occipitomental view, shows most clearly the entire facial complex, thus rendering it the most helpful. Lateral skull films can show the anteroposterior position of the globe. Currently, however, CT scans in both the axial and coronal planes are the most accurate method of visualizing complex fractures. Three-dimensional (3D) CT scans or reconstructions are available in many centers. However, they add little to the acute management of facial fractures over what can be learned from routine CT scans. Mandibular x-ray evaluation is best obtained with the panorex (panoramic x-ray) view. This specialized x-ray is superior to plain films of the mandible. However, in most facilities, the patient must be upright, a difficult position for the patient with multiple injuries.

After facial fractures are identified, the urgency of their treatment is assessed. Urgency depends on the likelihood of continued bleeding, cerebrospinal fluid (CSF) leak, or loss of airway because of shifting oropharyngeal structures. Early consultation with all services that treat facial fractures should be made. If the patient is stable and treatment is not urgent, repair of the facial fractures may be appropriately delayed for up to 5 to 7 days without adverse effects. This interval allows adequate time for evaluation and treatment of other injuries and for reduction of facial edema. CT scan examination can also evaluate mandibular injury.

The principal goal of facial fracture reconstruction is the restoration of normal (premorbid) function and appearance. This goal is achieved by precise, anatomic reconstruction of all fractured bone segments, usually by open reduction and internal fixation. Although closed reduction may be adequate for simple fractures, internal fixation with interosseous wires or with plates or screws is usually performed. The bony pieces should be replaced if possible into the defect. If these bony fragments are unusable, immediate bone grafts should be considered, providing there is adequate soft tissue surrounding the structures. Recently, 3D CT reconstruction and computer-generated models of the facial skeleton have become useful tools for fracture analysis and surgical planning because it enables surgeons to see the extent of fracture lines and the spatial displacement more clearly. These modalities, however, are much less useful in minor facial trauma.

Mandibular Fractures

Mandibular fractures often occur in facial trauma. They are rarely isolated to one location. Because of the ring structure of the mandible, 94% of patients with mandibular fractures have associated fractures in a second area

of the mandible. When sufficient force is applied at one point to produce a fracture, a second fracture site is likely because the force is transmitted to the entire ring. Some regions are more commonly associated with multiple fractures (Figure 24-19). Fractures of the mandibular condyle are often associated with fractures of the symphysis and the corresponding condyle on the contralateral side. Mandibular body fractures are associated with fractures of the contralateral mandibular angle.

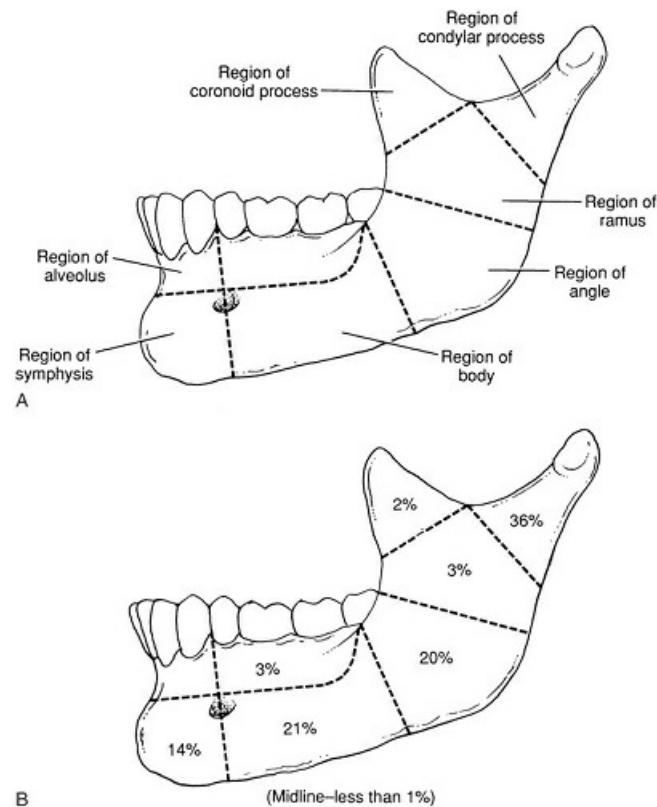

Figure 24-19 A, Anatomy of the mandibular regions. B, Frequency of fractures by mandibular region. (From Lawrence PF. *Essentials of Surgical Specialties*. 3rd ed. Philadelphia, PA: Lippincott Williams & Wilkins; 2007.)

The classification of mandibular fractures is similar to that of long bone fractures. Closed fractures show no break in the overlying skin or mucosa. Open fractures, extremely common in the mandible, involve an external or internal (intraoral) wound associated with the fracture site. Although the overlying skin may not be broken, fractures into the tooth-bearing area are essentially open and should be treated as such. Antibiotic prophylaxis is recommended for any patient with an open fracture. Penicillin covers most oral bacteria, and clindamycin can be used for patients with a penicillin allergy. Alveolar or dentoalveolar fractures involve the alveolar process, but no other portions of the main body of the bone. These fractures are more common in the maxillary than in the mandibular area. Multiple fractures are common. (Anatomically, most adult mandibular fractures occur in the condylar area. The mandibular body in the molar region is the next most common location, followed by the angle of the mandible.)

Dislocation of the mandibular condyle is occasionally seen and may be unilateral or bilateral. Signs are inability to close the jaw, malocclusion, and pain. The dislocation is reduced by pressing downward on the mandible and sliding it posteriorly into position. Because the muscles of mastication (primarily the masseter

and temporalis) quickly go into spasm, reduction may require sedation and occasionally general anesthesia. Recurrence is common.

Evaluation

The first priority in evaluating the patient with a mandibular fracture is assessment of the airway. Manual displacement of the mandible forward usually relieves obstruction by the tongue. In some cases, emergent definitive airway management is needed. Routine complaints include alteration of normal **dental occlusion**, abnormal position of the teeth, and abnormal mobility of the mandible. Manual palpation shows disjointed movement of the mandible and some separation between mandibular fragments. Patients almost uniformly have pain. The presence of crepitus because of the fracture is unusual in mandibular fractures but is virtually pathognomonic of a fracture. Patients may also have lacerated gingiva or mucosal ecchymosis. Occasionally, patients have anesthesia in the lower teeth secondary to injury or contusion of the inferior alveolar nerve.

Fractured mandibles are usually displaced. Appreciation of the normal pull of the muscle of mastication can be used to predict motion of the mandibular fragments. By evaluating the location of the mandible fracture and the angle of the fracture, and taking into account the location of muscle insertion and the vector of pull, it is possible to accurately predict the direction of displacement and estimate the ultimate stability of the fracture. If the normal muscle pull tends to reduce the mandibular fracture, the fracture is favorable. If the normal muscle pull tends to distract the bony fragments, the fracture is unfavorable. This distinction can be helpful in determining whether a closed reduction is adequate or an open reduction is needed.

Treatment

Treatment methods include closed reduction (maxillo-mandibular fixation), open reduction with internal fixation, and external fixation (primarily used for infected wounds or for significant loss of bony segments). A minimally displaced fracture can be treated by closed reduction (wiring the teeth together into normal occlusion). Good dentition, with reliable and stable occlusion, is necessary for this type of treatment. This method involves the placement of maxillary and mandibular arch bars that are wired or banded together in interdental fixation. In adults, 4 to 6 weeks of fixation is necessary; 2 to 4 weeks is necessary in children. Open reduction, with direct visualization of the fractures and wiring or plating in some configuration, is often necessary. This method provides better approximation of the fracture site. In addition, internal fixation prevents displacement and movement of the fracture, which provides a more precise restoration of occlusion. Open reduction is accomplished either extraorally (through a neck incision) or intraorally. Interdental fixation is almost always used with internal fixation methods to help with fracture alignment. The concept is to align the fractured bone with stable, unfractured bone. This allows a stable platform to build on for fixation of the fractured segments. The open technique has a higher incidence of infection (4% to 5%) than the closed technique. However, it allows earlier mandibular movement, with reduced morbidity from immobilization because of tightening of the muscles of mastication. External fixation with an external appliance may be used in complicated fractures, severely infected fractures, or fractures with significant bone loss.

During the period of interdental fixation, attention to oral hygiene is necessary. Although it is difficult to brush the teeth normally, frequent cleansing with a pulsatile water hygiene device and the use of mouthwash can be very helpful.

Complications

Mandibular fractures may have multiple complications. Delayed healing occurs in the presence of inadequate or loosened fixation, an infection, or a fault in the reduction and fixation technique. Loosened fixation is associated with initially poor technique, poor patient compliance, or secondary infection. Malunion is caused by a lack of adequate treatment or a lack of patient compliance with proper oral hygiene and wound care. Malunion essentially allows healing to take place in a nonanatomic position. It causes significant functional difficulty because of the resultant malocclusion. Malunion may require further surgery. Nonunion is caused by delayed healing, which often occurs secondary to inadequate fixation or infection. Nonunion may require secondary bone grafting, external fixation, or bone transport.

Special Cases

Mandibular condyle fractures deserve separate consideration. Patients routinely have tenderness and pain in the preauricular area. The mandible may deviate toward the fractured side on opening because of pterygoid muscle function. Mandibular movement is limited, and there may be malocclusion and preauricular swelling. On examination, there is pain on palpation of the anterior wall of the external auditory canal. Occasionally, hemotympanum or external auditory canal laceration is noted. (Radiographically, a panorex view is the best diagnostic tool. CT scan is rarely helpful in evaluating a difficult mandibular fracture.)

Treatment of mandibular condyle fractures is usually by closed reduction, which is accomplished by interdental fixation with the patient in correct occlusion. When adequate occlusion cannot be obtained by closed reduction, open reduction of the condylar fracture is indicated. Complications of mandibular condyle fractures include ankylosis, temporomandibular joint dysfunction, limited postoperative motion, malocclusion, occasional sequestration of a dislocated fragment, and chorda tympani nerve damage (especially with dislocation). In children, aseptic necrosis, with disruption of mandibular growth, may occur. Rarely, seventh nerve paralysis occurs in association with open reduction.

Edentulous patients with mandibular fractures present a therapeutic problem. Signs and symptoms are the same as for patients with dentition. However, bilateral body fractures are more common because of the atrophy of the mandibular segment in that area. Edentulous patients also have a much higher incidence of nonunion because of poor bone stock and reduced strength of the small atrophic mandible.

Zygomatic Maxillary Complex Fractures

The anatomy of the zygomatic and orbital regions has several important features. The orbit is composed of the maxilla, lacrimal, frontal, sphenoid, palatine, zygoma, and ethmoid bones. The orbital rims are composed of a confluence of bones that is relatively strong. By comparison, the floor and walls of the orbit are composed of bone that is thin and easily fractured. The eyelids are attached by ligaments at the medial and lateral canthi. The lateral canthal ligament is attached to the zygoma, and the medial canthal ligament is attached to the lacrimal bone. Each canthus may be displaced by certain fractures. The orbit also contains (and protects) many important structures. Cushioned within a layer of periorbital fat are the globe, optic nerve, ophthalmic artery, extraocular muscles, and their accompanying nerves. Injury to these structures in specific fractures is not uncommon.

Evaluation

Periorbital injuries and fractures are extremely common (Figure 24-20). Patients routinely have chemosis (subconjunctival hematoma), which causes a ballooning effect of the conjunctiva and swelling over the cheek area. Palpation, however, shows flatness of the cheek bones (malar eminence) on that side. The injury may be missed if the examiner is unaware that overlying edema tends to mask this depression. Patients may have limited mandibular opening because the depressed zygomatic arch impinges on the temporalis muscle as it inserts on the coronoid process of the mandible. These patients may have anesthesia in the distribution of the infraorbital nerve, which traverses the floor of the orbit. Oblique canting of the eye may be caused by a depression of the lateral palpebral fissure because of displacement of the lateral canthus (Figure 24-21). Periorbital edema and ecchymosis are also present. Careful evaluation may show **enophthalmos**, diplopia (secondary to entrapment of periorbital), and step-offs at the inferior and lateral rims. The patient should be examined for intraoral buccal ecchymosis. Limitation of gaze in multiple planes is associated with corresponding entrapment of orbital contents. Loss of integrity of the orbital floor may allow herniation of orbital contents into the maxillary antrum, with downward displacement of the globe.





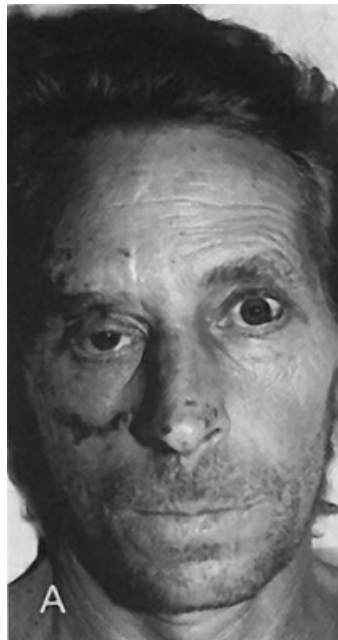

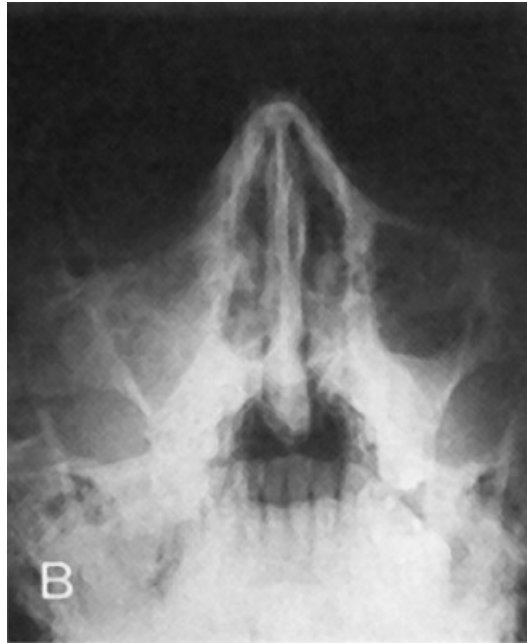

Figure 24-20 A, Grossly displaced right zygomatic maxillary complex fracture. B, X-ray showing the fracture lines and clouding of the right maxillary sinus. (From Lawrence PF. *Essentials of Surgical Specialties*. 3rd ed. Philadelphia, PA: Lippincott Williams & Wilkins; 2007.)

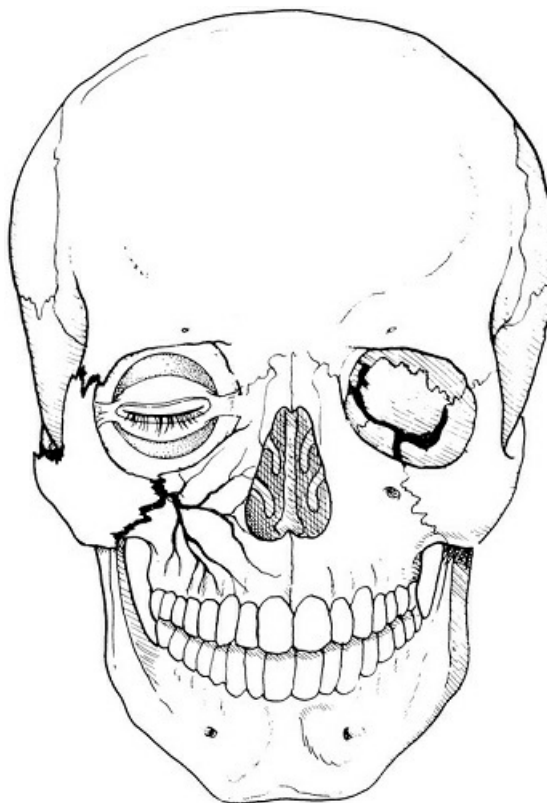

Figure 24-21 Zygomaticomaxillary complex fracture. The fracture through the infraorbital rim extends through the infraorbital foramen, where it can injure this sensory nerve. (From Lawrence PF. *Essentials of Surgical Specialties*. 3rd ed. Philadelphia, PA: Lippincott Williams & Wilkins; 2007.)

The patient should be evaluated with routine facial x-rays, which often show separation of the frontozygomatic suture, fractures or fragments of the lateral maxilla, orbital-rim discrepancies, and opacification of a maxillary sinus. Unilateral opacification of a maxillary sinus is considered a presumptive sign of a facial fracture until proven otherwise. A submental vertex view is important because it may show depression of the zygomatic arch. CT scans in the axial and coronal planes most clearly define the location of fractures.

Treatment

Treatment of zygomaticomaxillary complex fractures usually requires open reduction with internal fixation of the fracture segments at several locations. Orbital floor exploration may be necessary to rule out floor fracture. The infraorbital nerve is commonly contused. Consequently, there is some anesthesia to the area of its distribution. Return of sensation may take several weeks or months, although in some cases, anesthesia of varying degrees may persist. However, this nerve is rarely lacerated.

Complications

Because of the possibility of ocular injury in any significant facial injury, ophthalmologic evaluation and consultation should be sought if an injury is suspected. Blood observed in the anterior chamber or retrobulbar hematoma, usually diagnosed by pain, periorbital ecchymosis, and/or proptosis of the globe, occasionally occurs and should be treated immediately. In addition, the optic nerve may be involved, and loss of vision may occur. The presence of any of these symptoms requires immediate ophthalmologic consultation. Residual entrapment of orbital contents may occur after treatment. If residual entrapment occurs, reexploration is required. Late **enophthalmos** can occur and may be secondary to atrophy of periorbital fat with retrusion of the intraorbital structures. Surgical correction depends on the symptoms. It is critical to assess vision before any type of reduction. Visual changes following surgery can occur because of bone fixation. Immediate evaluation is critical in order to prevent permanent injury.

Orbital Blow-Out Fractures

A **blow-out fracture** of the orbit is a relatively common fracture complex. It is an isolated fracture of the orbital floor. A segment of the orbital floor and a portion of the periorbital contents are displaced downward into the maxillary sinus, with or without extraocular muscle entrapment. In a pure blow-out fracture, there is no infraorbital rim fracture. However, a blow to the globe may transmit force to the orbital floor, causing the thin bone to break. Alternatively, a blow to the orbital rim may momentarily deform the rim, causing the floor to buckle and break without fracturing the rim. Either mechanism causes the floor to fracture into the maxillary antrum, creating a blow-out of the orbital region.

Evaluation

The patient may present with reduced extraocular muscle function and some diplopia. Evaluation may be difficult because of surrounding swelling, edema, and ecchymosis. There may be some evidence of enophthalmos, and anesthesia of the infraorbital nerve and some inequality in pupil height may be noted. Because these findings are relatively mild in most cases, radiographic confirmation is usually indicated. Plain radiographs rarely show any findings other than clouding of the maxillary sinus. CT scans more accurately

show fractures (Figure 24-22).

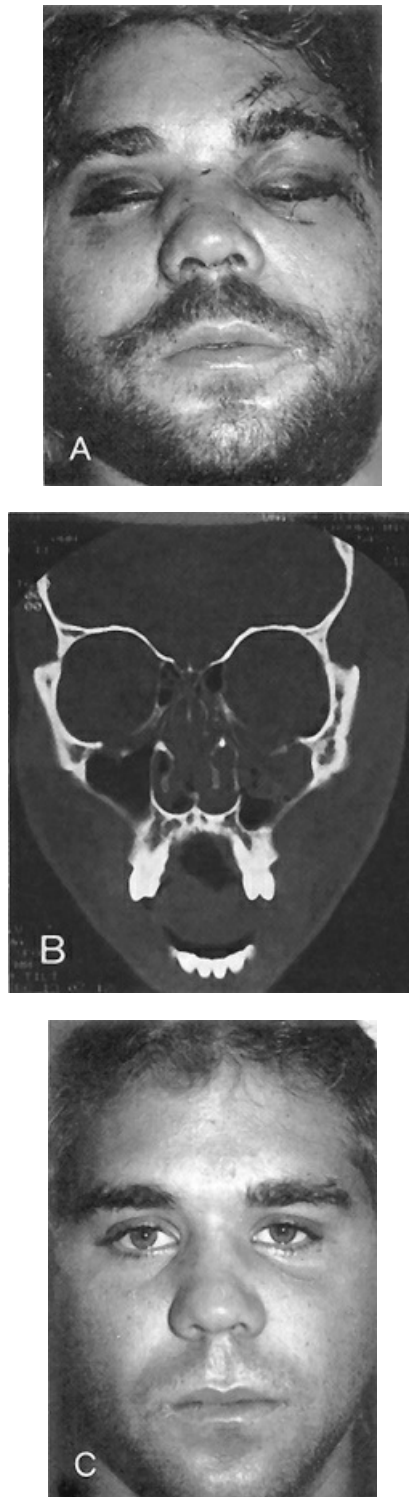

Figure 24-22 A, A patient who was beaten in an assault. B, Coronal computed tomography scans show bilateral orbital floor (blow-out) fractures. C, Only the left orbital floor fracture was symptomatic and required reconstruction. (From Lawrence PF. *Essentials of Surgical Specialties*. 3rd ed. Philadelphia, PA: Lippincott Williams & Wilkins; 2007.)

Treatment

Operative treatment of orbital floor fractures depends on the associated symptoms. Patients with minimal orbital floor fractures and who are asymptomatic or who report transient diplopia require no treatment. However, persistent diplopia, enophthalmos, displacement of the globe into the maxillary sinus, and a large fracture seen on CT scan are indications for operative repair. This repair involves exploration of the orbital floor, reduction of periorbital contents back into the orbit, and reconstruction of the orbital floor with bone grafts (usually autogenous cranial bone, rib, or allogeneic rib) or prosthetic materials (e.g., vitallium, titanium mesh, or resorbable plates). Long-term complications are usually posttraumatic enophthalmos or diplopia, especially if the fracture was inadequately treated.

Nasal and Nasoethmoidal Fractures

The nasal bone is the most commonly fractured bone of the face because of its relative weakness and prominent position. The thin nasal bones fuse laterally with the frontal process of the maxilla and superiorly with the frontal bone. Internally, the perpendicular plate of the ethmoid articulates posteriorly with the sphenoid and the vomer. In addition, the cartilaginous skeletal anatomy consists of upper lateral, lower lateral, septal, and accessory cartilages.

Evaluation

The mechanism of injury affects the nature of the fracture. Anterior blows usually produce a comminuted fracture, with flattening of the bridge or telescoping (shortening) of the nose. Lateral blows depress the affected side and cause a convex deformity on the other side. Patients always have significant swelling, which may make precise examination of nasal deformities difficult. **Epistaxis**, facial asymmetry, nasal airway obstruction, and periorbital ecchymosis are usually signs. However, crepitus over the nasal bones and septal hematomas are not uncommon.

Nasoethmoidal fractures cause all of the above-mentioned symptoms as well as telecanthus (increase in the inner canthal distance) and severe depression of the nasal bridge, usually with telescoping of the nasal bones and fractures of the inferior orbital rims. CSF rhinorrhea, pneumocephalus, or anosmia may also be present. Simple nasal fractures are best evaluated by physical examination alone. Nasoethmoidal fractures require visualization by CT scans. Comparison of the patient's appearance with previous photographs is helpful in determining the extent of deformity.

Treatment

Treatment of nasal fractures can rarely be achieved early because of the amount of edema that rapidly develops. After the edema resolves (usually 3 to 4 days), operative repositioning of the nasal bones, or closed reduction, may be achieved. Delays of longer than 10 days make closed reduction difficult. Septal hematomas should be drained immediately, because undrained hematomas may produce pressure necrosis of the septum or such secondary problems as saddle nose deformity. Further description of septal hematoma can be found in Chapter 27. Repositioning of the nasal septum may be required. The nasal bones are usually stabilized with external splints and internal packs. Patients who have obvious nasal deformities and minimal or no acute swelling may have old nasal fractures that cannot be treated with closed reduction.

Nasoethmoidal fractures usually require open reduction and internal fixation. Although a number of approaches are used, the best is through a bicoronal incision that allows exposure of the glabellar, medial

canthal, and superior orbital regions. Significant lacerations may also be used as an approach to the fractures. The goal of fixation is to reestablish or repair the nasal pyramid, medial canthal region, medial orbits, and normal restoration of the intercanthal distance. Interosseous wiring, plate-and-screw fixation, transnasal wiring of the medial canthal ligaments, and immediate bone grafting may be used.

Complications

Postoperatively, nasal and nasoethmoidal fractures may be complicated by residual nasal and septal deformities, with resultant nasal airway obstruction. Deformities of the medial canthi are common. They are usually caused by inadequate treatment and produce telecanthus, which requires secondary correction. CSF rhinorrhea may complicate more significant fractures. This rhinorrhea usually ceases after adequate fracture fixation, but complex neurosurgical procedures are occasionally needed. Damage to the lacrimal apparatus is common and is repaired secondarily.

Maxillary Fractures

Maxillary fractures may be subdivided according to the **LeFort classification**. Although not all fractures fit this classification, it remains useful.

LeFort I Fractures

A LeFort I fracture is a transverse fracture that extends through the maxilla and pterygoid plates above the floor of the maxillary sinus (Figure 24-23A). The etiology is usually traumatic and most commonly involves a central midline blow. The patient has consistent findings of malocclusion and mobility of the maxilla. On examination, patients have ecchymosis in the buccal vestibule, some crepitus in the maxillary area, and false motion of the lower maxilla, with stability of the upper nose and orbits. Patients occasionally have airway obstruction, noticeable lengthening of the face, nasal septal deformities, and paresthesia in the distribution of the infraorbital nerve. Such patients should be evaluated by routine facial x-rays and CT scans if appropriate.

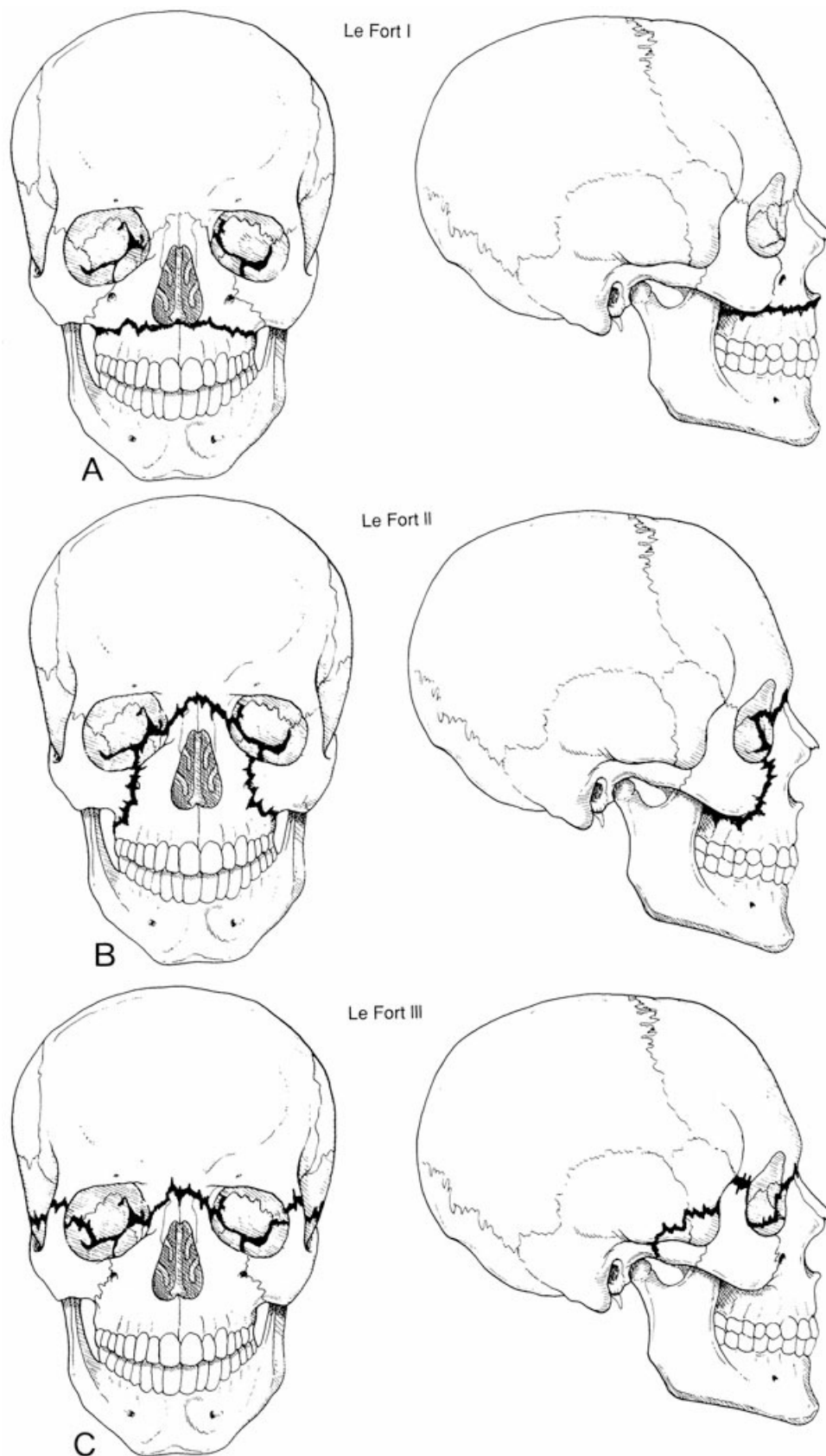

Figure 24-23 The LeFort classification of maxillary fractures. A, LeFort I fracture. B, LeFort II fracture. C, LeFort III fracture. (From Lawrence PF. *Essentials of Surgical Specialties*. 3rd ed. Philadelphia, PA: Lippincott Williams & Wilkins; 2007.)

Treatment of LeFort I facial fractures involves establishing the mandible as a foundation on which to base other repairs. Therefore, mandibular injuries are usually repaired before maxillary injuries. In most cases, intermaxillary fixation, with or without internal plate fixation, provides sufficient reduction and stabilization. Bone grafts may also be needed if severe comminution is present. Complications of LeFort I facial fractures often include malocclusion, paresthesia, nasal septal deformities, and facial asymmetry.

LeFort II Fractures

A LeFort II fracture is a zygomatic midfacial fracture with a floating, pyramid-shaped fragment (Figure 24-23B), from which the term *pyramidal fracture* is derived. The central portion of the face is free-floating, but the lateral orbits and cranium are stable. The patient has flattening of the naso-orbital region and mobility across the nasal bridge. **Epistaxis** is common. The maxilla is mobile and moves with the nasal bridge and the medial component of the inferior rim. The lateral orbital rim and forehead remain stable. Open-bite deformities and malocclusion are also common. Palpation along the orbital rims and nasofrontal areas usually shows step deformities. CSF leaks are relatively common. The patient may also have some lengthening of the midface and paresthesia of the infraorbital nerve. Diplopia and reduced intraocular muscle function may occur when there is significant disruption of the orbital floor. Although most fractures are diagnosed on physical examination, a CT scan is usually indicated.

Treatment involves restoration of the anatomic configuration and structure. Intermaxillary fixation is performed after stabilization of mandibular fractures. Direct fixation in the areas of the lateral maxilla, infraorbital rim, and nasofrontal angle is achieved with plate-and-screw fixation, which allows early motion and release of intermaxillary fixation. Bone grafts are used, if necessary, in cases of severe comminution or bone loss.

Basic complications of the LeFort II facial fracture are the same as those of the LeFort I fracture. If the fracture is incorrectly or inadequately corrected, the midface might be lengthened. There is a higher incidence of orbital injuries, CSF leaks, nasal deformities, and midface abnormalities involving the lacrimal system.

LeFort III Fractures

A LeFort III fracture is a severe fracture that completely separates the midface from the upper face (craniofacial disjunction) (Figure 24-23C). The signs and symptoms of LeFort III fractures are similar to those of LeFort II fractures, with additional signs associated with basilar skull fractures. Depressed zygomatic arches are often found, with the inferior orbital rims intact. Relatively common findings are **Battle's sign** (ecchymosis in the mastoid region), bilateral orbital ecchymosis (raccoon eyes) (Figure 24-24), CSF otorrhea, and hemotympanum.



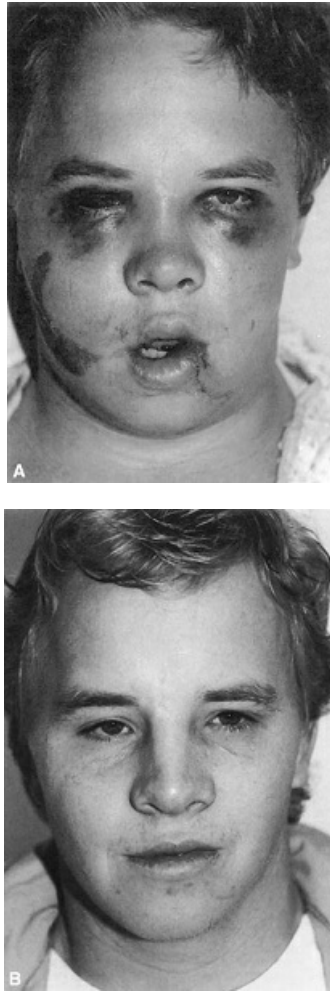

Figure 24-24 A, A patient with multiple facial fractures, including a LeFort III fracture. Note the raccoon eyes. B, After fracture fixation and facial reconstruction. (From Lawrence PF. *Essentials of Surgical Specialties*. 3rd ed. Philadelphia, PA: Lippincott Williams & Wilkins; 2007.)

Diagnosis depends on the facial examination. On manipulation of the maxilla, movement is felt at the frontonasal angle and frontozygomatic sutures. However, the entire midface remains intact. Zygomatic arch fractures are also palpated. Radiographic diagnosis is usually made by CT scans, which also evaluate cranial vault fractures and intracranial injuries.

As in other facial fractures, the goal is anatomic restoration of the fracture complex. The general treatment protocol is the same as that for LeFort II fractures, except that the inferior orbital rims are no longer available for superior stabilization. Thus, stabilization must be achieved at the frontozygomatic sutures and zygomatic arches. Complications of LeFort III facial fractures are the same as those of LeFort II facial fractures, with the possible addition of injuries to the cranial base, with neurologic damage.

Panfacial Fractures

Patients who have facial trauma because of high levels of kinetic energy (e.g., high-speed motor vehicle crashes) often have multiple fracture complexes (Figure 24-25). When they involve all areas of the face, they are known as panfacial fractures. The same principles of diagnosis and treatment that are used in isolated fracture complexes are applied to these complex injuries. To avoid serious soft tissue contraction of the

overlying facial skin, early fixation is usually indicated. Sequencing of fracture repair varies from physician to physician, but the concept of stable fixation to those structures that are not fractured is critical.

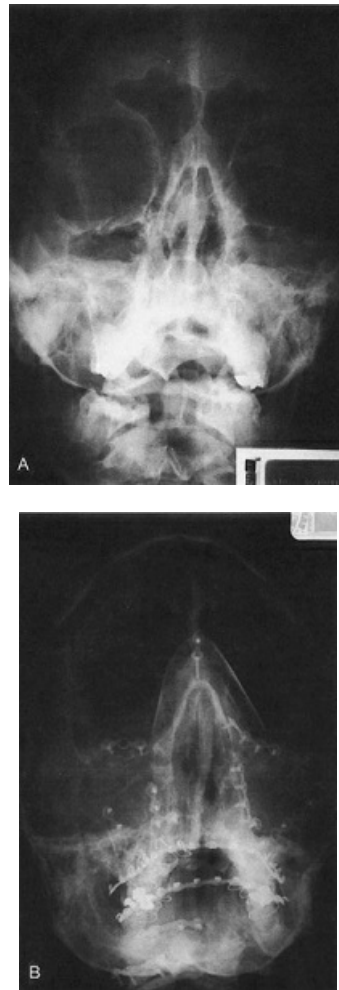

Figure 24-25 X-rays of a patient with panfacial fractures. A, Before fixation. B, After fixation with both intermaxillary fixation and rigid internal fixation. (From Lawrence PF. *Essentials of Surgical Specialties*. 3rd ed. Philadelphia, PA: Lippincott Williams & Wilkins; 2007.)

Cerebrospinal Fluid Rhinorrhea

CSF rhinorrhea occurs in as many as 25% of high-level midface injuries that involve the paranasal sinuses. Most of these cause leakage within the first 48 hours after injury. Less commonly, rhinorrhea occurs 5 to 7 days later. Clinically, CSF rhinorrhea is associated with a fracture of the cribriform plate and a dural tear in association with midface fractures. After this injury, the clear, watery CSF begins to leak out slowly. If the patient remains supine, fluid drains down the posterior pharynx and the patient may not be aware of any leakage. Nasal packing should be avoided, and any attempt at passing a nasogastric or nasotracheal tube is contraindicated.

Early reduction of facial fractures usually stops CSF leakage within a few days. Prophylactic antibiotics are used *only* perioperatively. If CSF rhinorrhea persists after fracture fixation, intracranial repair of the dural tear may be required. Accordingly, neurosurgical consultation is needed.

HAND SURGERY

The hand and upper extremity form a unique functional organ system that allows complex interaction between an individual and the environment. The hand both manipulates the external environment and receives sensations from it.

Because hand injuries are often seen in clinical practice, all physicians should have a basic knowledge of hand anatomy and injuries to assess the need for primary treatment or referral. Because definitive treatment of the hand is usually performed by a specialist, emphasis is given to diagnosis and early treatment of the injured or diseased hand. Second only to back injuries, injuries to the hand and upper extremity are the most common reason for loss of work days in the United States.

Functional Anatomy and Examination

The hand is composed of multiple finely balanced units. Its intricate anatomy allows specialized and refined functions. Disturbance of these units, their interaction, or their innervation causes dysfunction and ultimate disability. To properly treat diseases and injuries of the hand, an understanding of its anatomy is essential. Hand anatomy is quite complex, but can be greatly simplified when broken down into its components. Therefore, hand anatomy is discussed in terms of its subsystems: nerves, muscles, tendons, bones, and blood vessels.

Terminology

In discussing hand anatomy, standard terminology should be used to avoid confusion. In addition, when describing hand injuries to a specialist, it is important to use a consistent, precise, and uniformly accepted vocabulary. In this way, injuries can be clearly delineated and safe treatment plans implemented.

The fingers should be named rather than numbered (i.e., thumb; index, long or middle, ring, and small fingers). The hand and digits have a dorsal and a volar, or palmar, surface. Each has a radial and an ulnar border (Figure 24-26). The volar surface of the hand has a thenar and a hypothenar eminence and a midpalmar area between the two. The thenar eminence is the muscle mass overlying the thumb metacarpal. The hypothenar eminence is the muscle mass overlying the small finger metacarpal. Each finger has a proximal, middle, and distal phalanx. Each finger has a metacarpophalangeal (MCP) joint, proximal interphalangeal (PIP) joint, and distal interphalangeal (DIP) joint. The thumb has only a proximal and distal phalanx, an MCP joint, and a single interphalangeal (IP) joint (Figure 24-27).

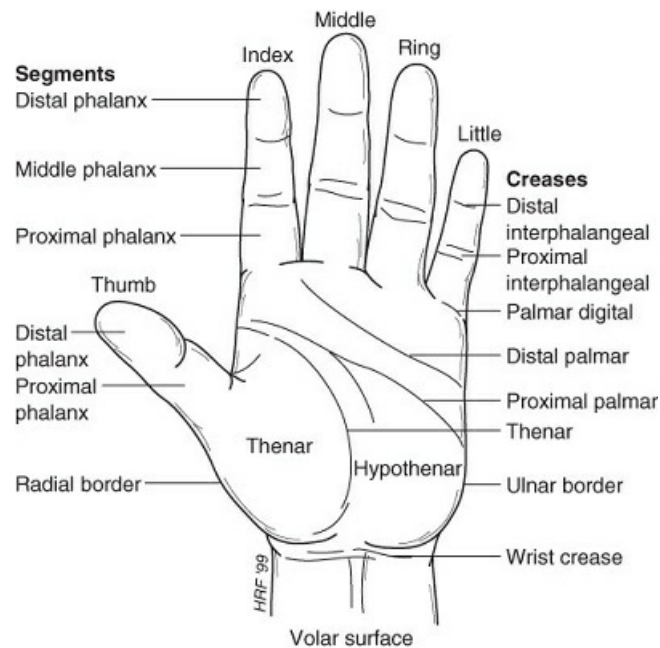

Figure 24-26 Surface anatomy of the hand. (From Lawrence PF. *Essentials of Surgical Specialties*. 3rd ed. Philadelphia, PA: Lippincott Williams & Wilkins; 2007.)

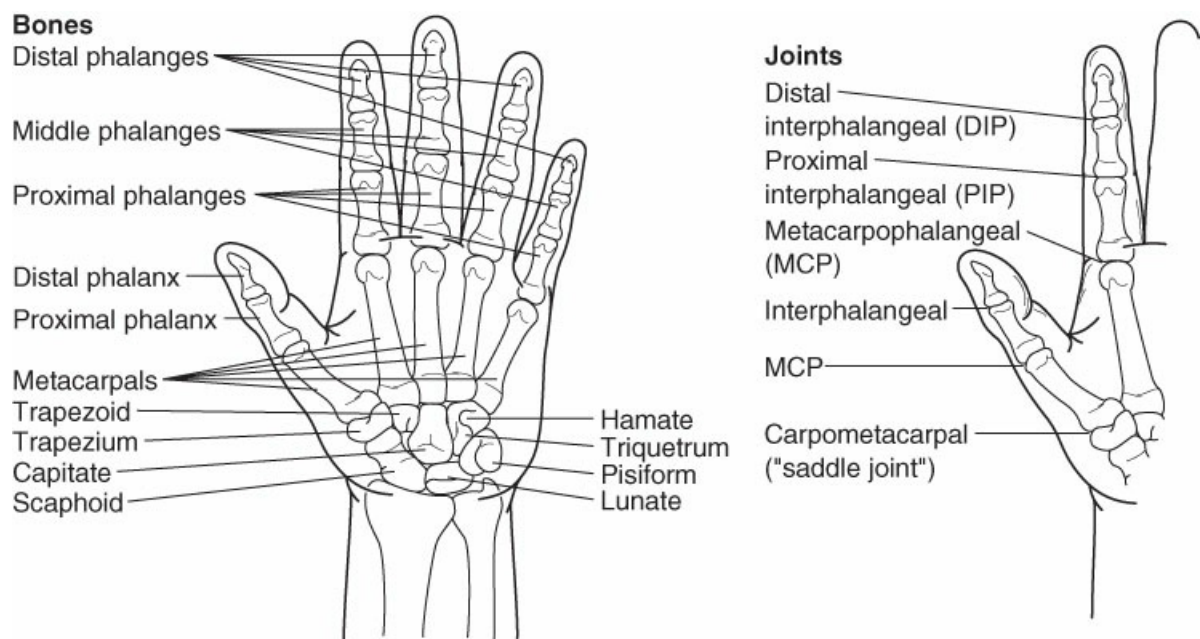

Figure 24-27 Skeletal structure of the hand and wrist. (From Lawrence PF. *Essentials of Surgical Specialties*. 3rd ed. Philadelphia, PA: Lippincott Williams & Wilkins; 2007.)

Nerve Anatomy and Evaluation

The hand is innervated by the median, ulnar, and radial nerves. The median nerve enters the hand at the wrist through the carpal tunnel accompanied by the nine extrinsic flexor tendons of the digits (Figure 24-28). The median nerve motor branch to the thenar musculature arises within the carpal tunnel or just distal to it. The common digital branches innervate the lumbrical muscles to the index and long fingers. The median nerve divides into sensory branches that serve the volar aspect of the thumb, the index and long fingers, and the

radial half of the ring finger (Figure 24-29A). The ulnar nerve enters the hand at the wrist accompanied by the ulnar artery through Guyon's canal. Within the hand, motor branches to the intrinsic muscles arise from the ulnar nerve. Digital branches provide sensation to the volar and dorsal aspects of the ulnar half of the ring finger and to the entire small finger (Figure 24-29B). The radial nerve (Figure 24-29C) lies dorsally. It provides sensation to the dorsal aspects of the thumb, the index and long fingers, and half of the ring finger. The motor component of the radial nerve innervates the muscles that extend the wrist and MCP joints and abduct and extend the thumb. Significant anatomic variation may occur in these innervation patterns.





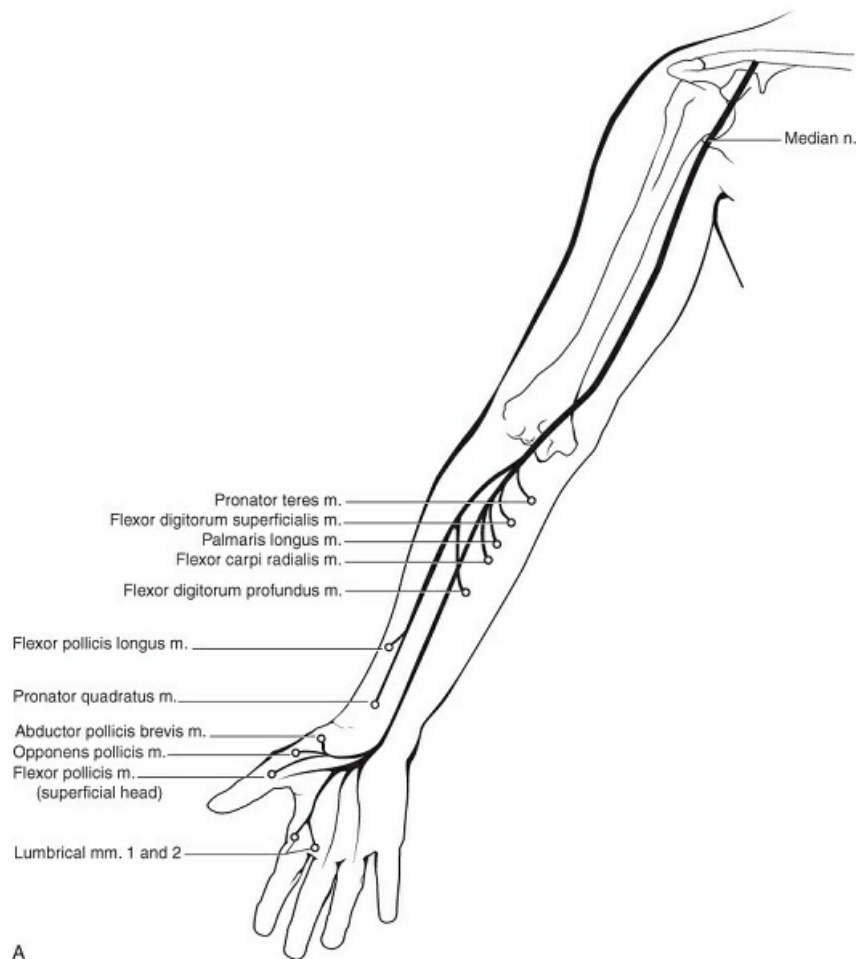

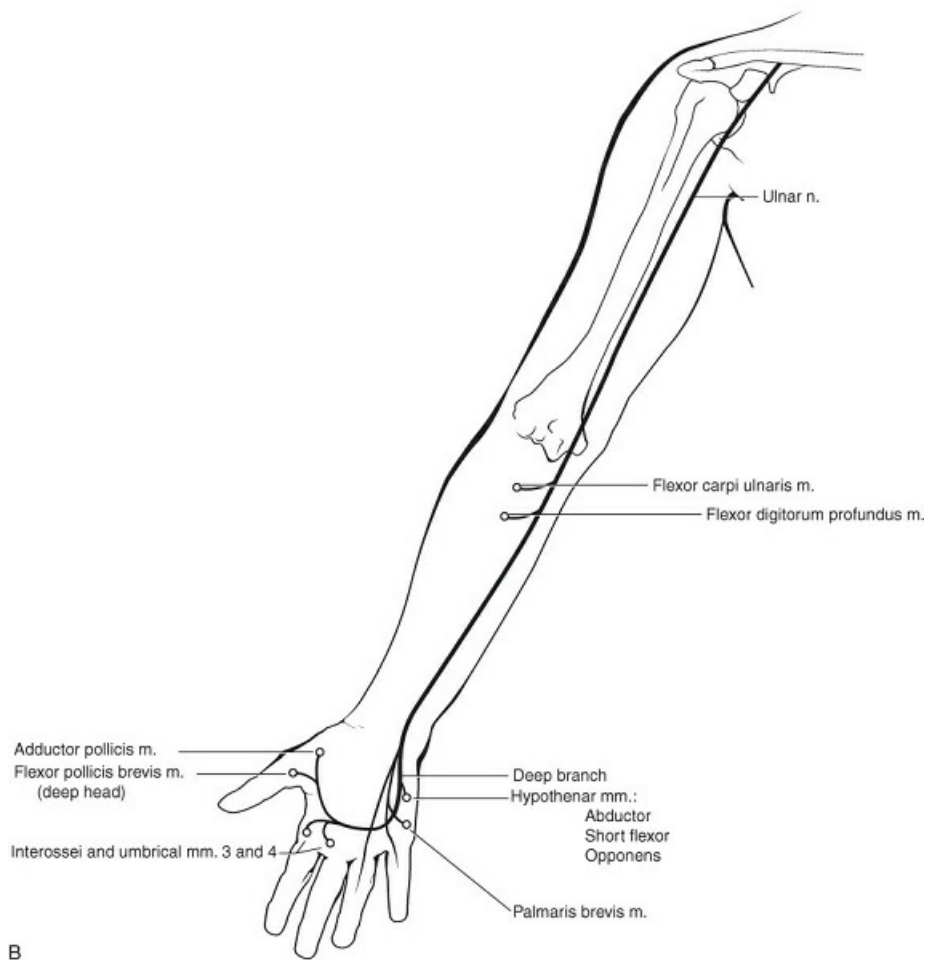

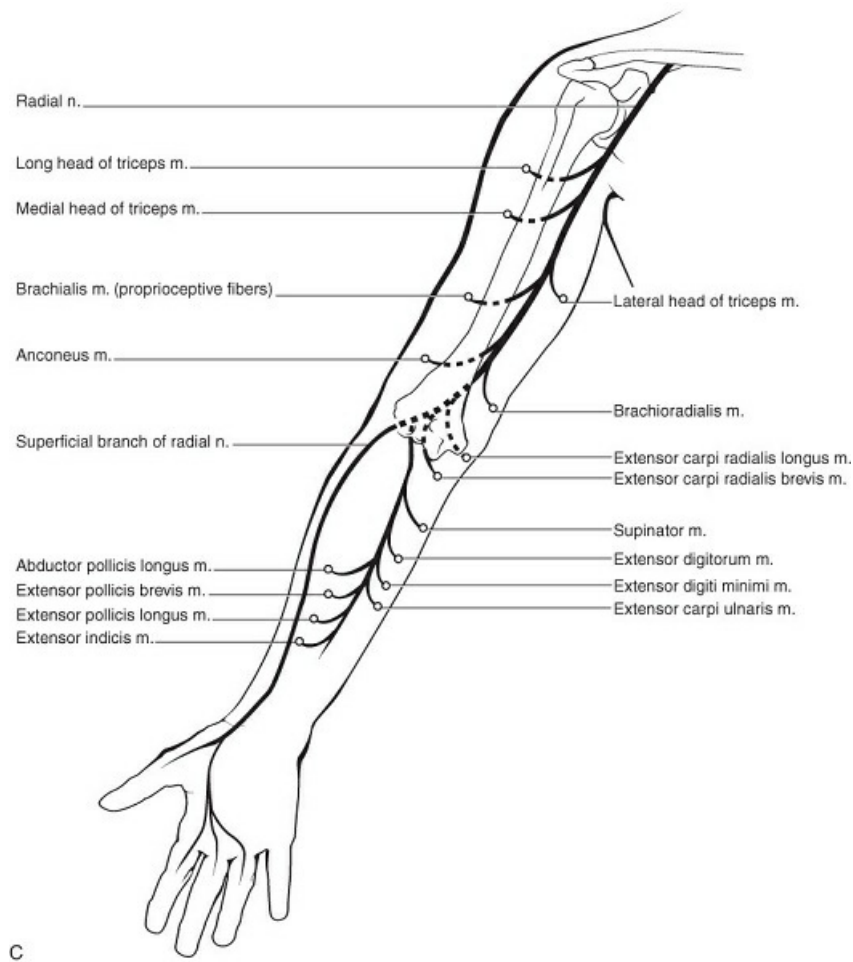

Figure 24-28 A, Muscles innervated by the median nerve in the forearm and hand. B, Muscles innervated by the ulnar nerve in the forearm and hand. C, Muscles innervated by the radial nerve in the forearm and hand. (From Lawrence PF. *Essentials of Surgical Specialties*. 3rd ed. Philadelphia, PA: Lippincott Williams & Wilkins; 2007.)



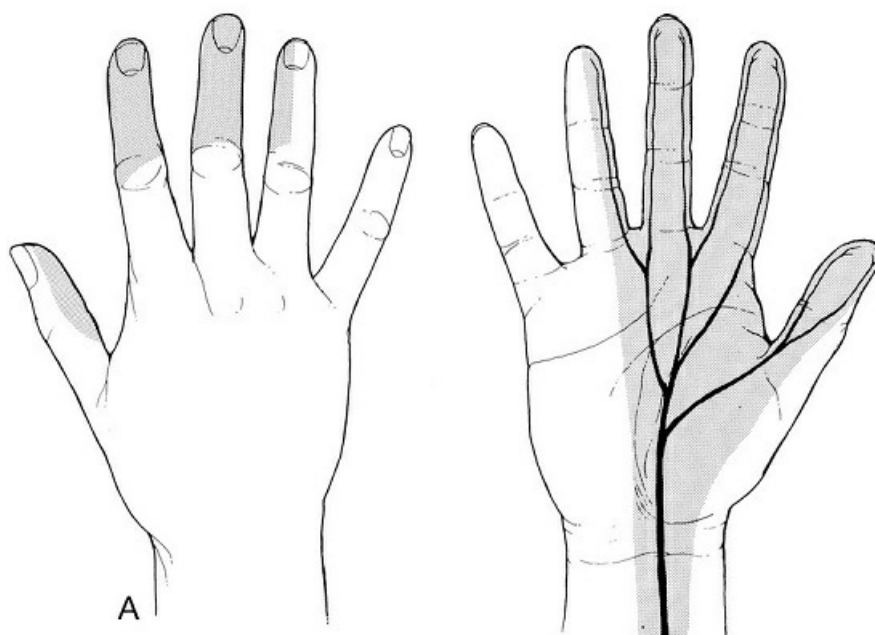

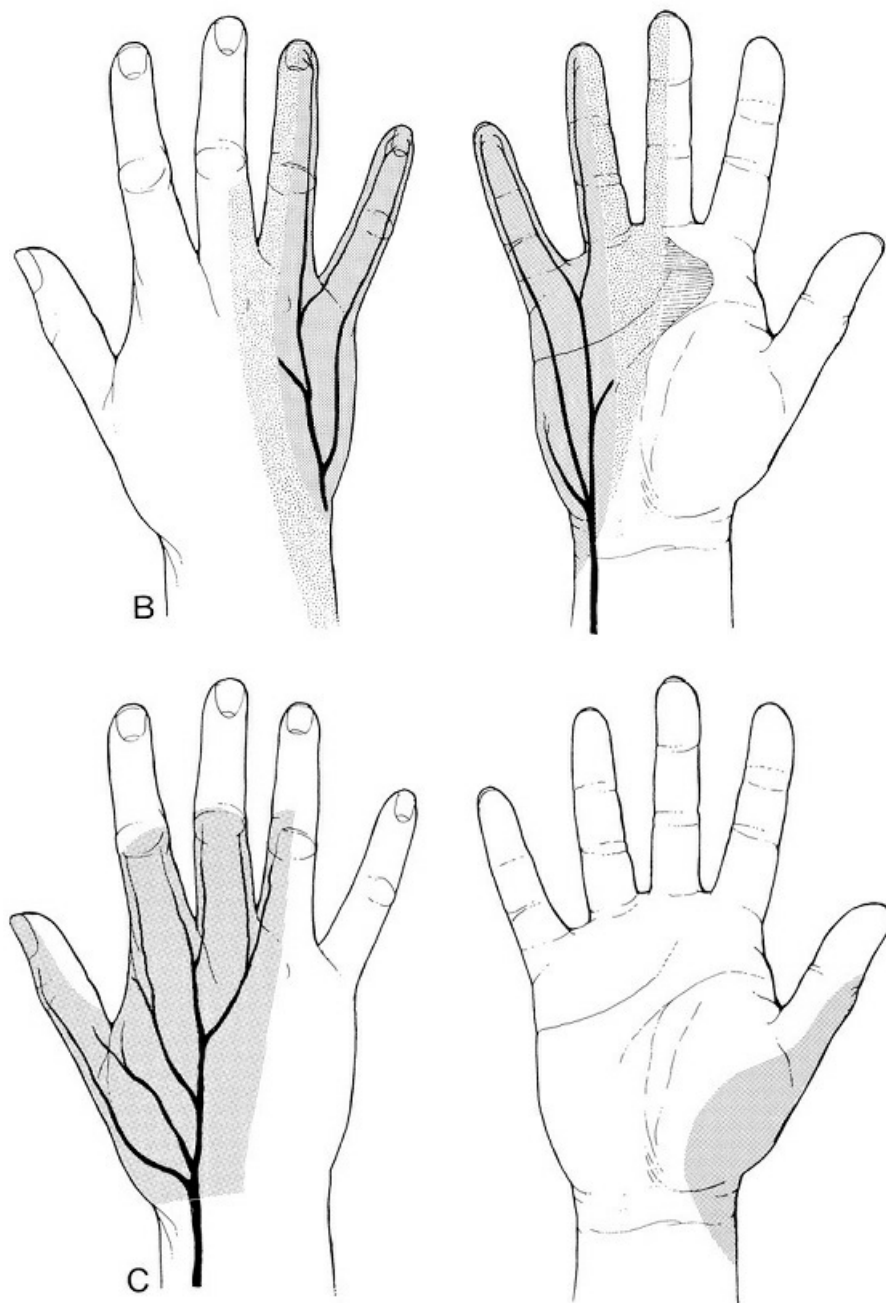

Figure 24-29 Sensory innervation of the hand. A, Median nerve. B, Ulnar nerve. C, Radial nerve. (From Lawrence PF. *Essentials of Surgical Specialties*. 3rd ed. Philadelphia, PA: Lippincott Williams & Wilkins; 2007.)

When examining the hand, tests of motor and sensory function of the nerves can be performed. Sensory function is usually tested by light touch from a wisp of cotton or fine filament, as well as by two-point discrimination. The patient is asked to look away from the hand during the examination. If it is not clear whether there is sensory loss, the examination is repeated later. Median nerve motor function is tested by assessing the ability to flex the fingers and to oppose the thumb and small finger. Because the thenar muscles are innervated by the median nerve, asking the patient to touch the thumb to the small finger tests distal median motor function. The interosseous muscles, which abduct and adduct the fingers, are innervated by the

ulnar nerve. The motor function of the ulnar nerve is tested by asking the patient to spread the fingers against resistance or to hold a piece of paper between opposing surfaces of adjacent fingers while the examiner attempts to withdraw it. The motor function of the radial nerve is tested by asking the patient to extend the wrist against resistance.

Motor Unit Anatomy

The muscles of the hand can be divided into extrinsic and intrinsic muscle groups. Extrinsic muscles, both flexors and extensors, have their origins in the forearm and their tendon insertions in the hand. Extrinsic flexors are located on the volar aspect of the forearm and are responsible for flexion of the digits and the wrist. Extrinsic extensors are located on the dorsal aspect of the forearm and produce extension of the wrist and digits. The intrinsic muscles have their origins and insertions completely within the hand.

Flexor Anatomy and Examination

Flexion of the MCP, PIP, and DIP joints is served by separate musculotendinous units. The lumbricals, which are intrinsic muscles, arise within the hand and insert into the proximal phalanges, crossing the MCP joint (Figure 24-30). These, along with the interossei, are responsible for MCP joint flexion and for DIP and PIP joint extension. The extrinsic flexors, the flexor digitorum superficialis and the flexor digitorum profundus, are responsible for flexion at the PIP and DIP joints, respectively.

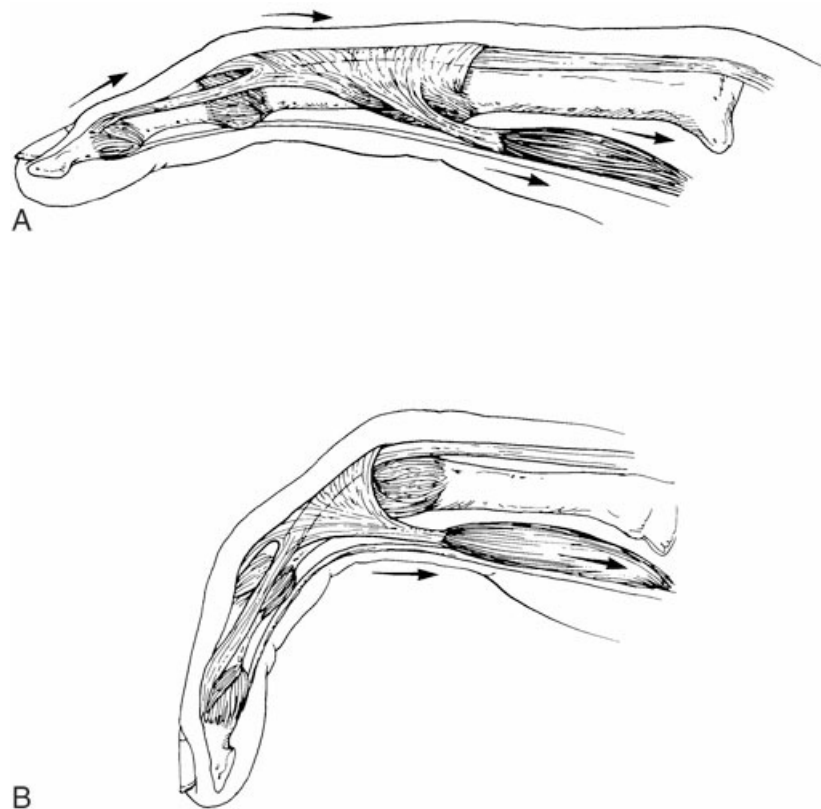

Figure 24-30 Anatomy and function of the lumbrical muscle. **A**, The insertion of the lumbrical muscle onto the extensor apparatus allows extension of the distal interphalangeal and proximal interphalangeal joints on contraction of the lumbrical muscle. **B**, Because the lumbrical tendon passes on the volar surface of the metacarpophalangeal joint, flexion of the metacarpophalangeal joint is achieved by contraction of the

lumbrical muscle. (From Lawrence PF. *Essentials of Surgical Specialties*. 3rd ed. Philadelphia, PA: Lippincott Williams & Wilkins; 2007.)

The flexor digitorum profundus muscle originates in the forearm and gives rise to four tendons that run through the wrist within the carpal tunnel to insert at the base of the distal phalanges of the fingers. Its function is tested by blocking flexion at the PIP joint of the involved finger and observing flexion at the DIP joint (Figure 24-31). Because a single muscle gives rise to all four deep flexor tendons, the flexor digitorum profundus acts as a unit, and independent DIP flexion is not observed. PIP flexion is achieved through the action of the flexor digitorum superficialis. This muscle is also located in the forearm and sends four flexor tendons through the carpal tunnel to ultimately insert on the base of the middle phalanges of the fingers. Separate muscle fibers give rise to each of the tendons, allowing independent flexion. To test the function of the flexor digitorum superficialis, passive extension of adjacent fingers is maintained (to block the deep flexor unit). Flexion of the PIP joint of the affected finger is observed (Figure 24-32). The flexor pollicis longus muscle has its origin in the forearm, and it inserts on the volar base of the distal phalanx of the thumb. Flexor pollicis longus function is tested by asking the patient to flex the IP joint of the thumb against resistance.

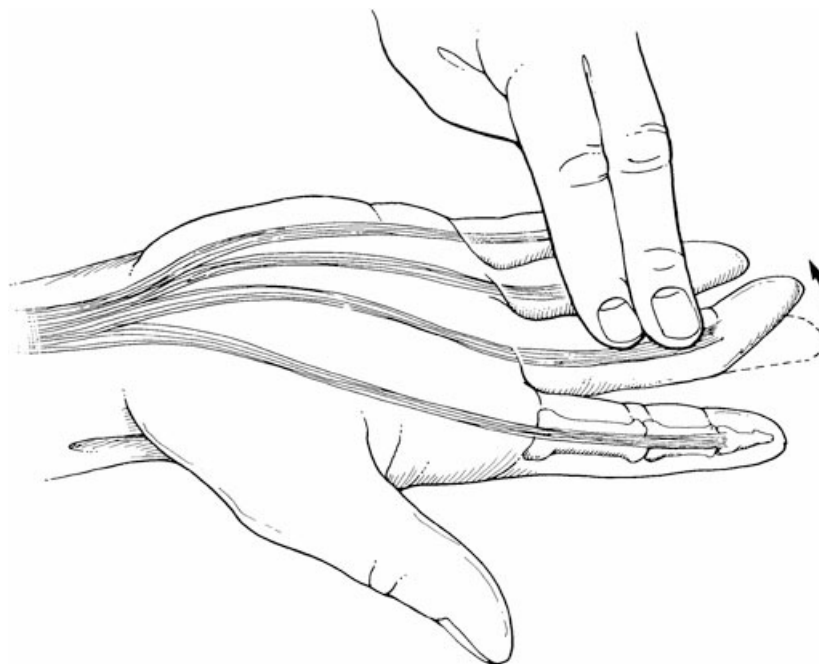

Figure 24-31 Examination of the flexor digitorum profundus. The integrity of the flexor digitorum profundus musculotendinous unit is examined by blocking flexion at the proximal interphalangeal joint and observing flexion at the distal interphalangeal joint of the finger. (From Lawrence PF. *Essentials of Surgical Specialties*. 3rd ed. Philadelphia, PA: Lippincott Williams & Wilkins; 2007.)

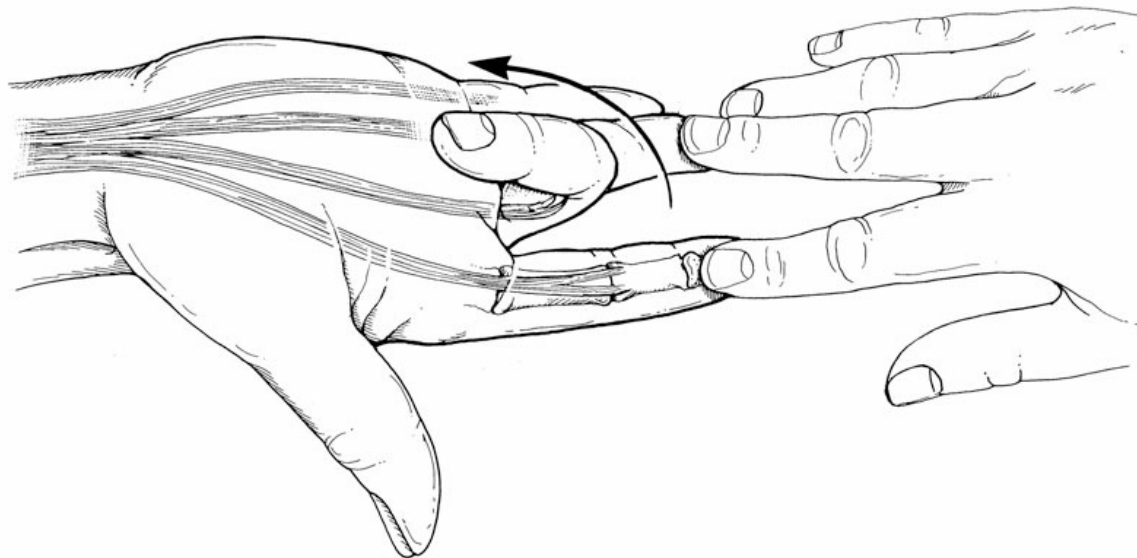

Figure 24-32 Examination of the flexor digitorum superficialis. Because the tendons of the flexor digitorum profundus have a common muscular origin, the action of this musculotendinous unit is blocked by maintaining adjacent fingers in extension. Flexion of the finger is then a function of only the flexor digitorum superficialis. (From Lawrence PF. *Essentials of Surgical Specialties*. 3rd ed. Philadelphia, PA: Lippincott Williams & Wilkins; 2007.)

Extensor Anatomy and Examination

Finger extension is achieved through the action of both intrinsic and extrinsic muscles that insert into a complex tendinous system on the dorsum of the fingers (extensor apparatus) (Figure 24-33). The extensor digitorum communis is a common extrinsic extensor muscle that inserts onto the extensor apparatus and provides MCP extension, as a unit, of the index, long, ring, and small fingers. Independent extension of the index and small fingers is provided by two independent extensors (extensor indicis proprius and extensor digiti quinti minimi, respectively). PIP and DIP joint extension is achieved through an interplay of the common extensors and the intrinsic muscles of the hand (lumbricals and interossei). The intrinsic muscles travel volar to the axis of rotation of the MCP joint to insert into the lateral bands of the extensor apparatus (see Figure 24-30). This unique position allows the intrinsic muscles to act as flexors at the MCP joint and as extensors at the PIP and DIP joints.



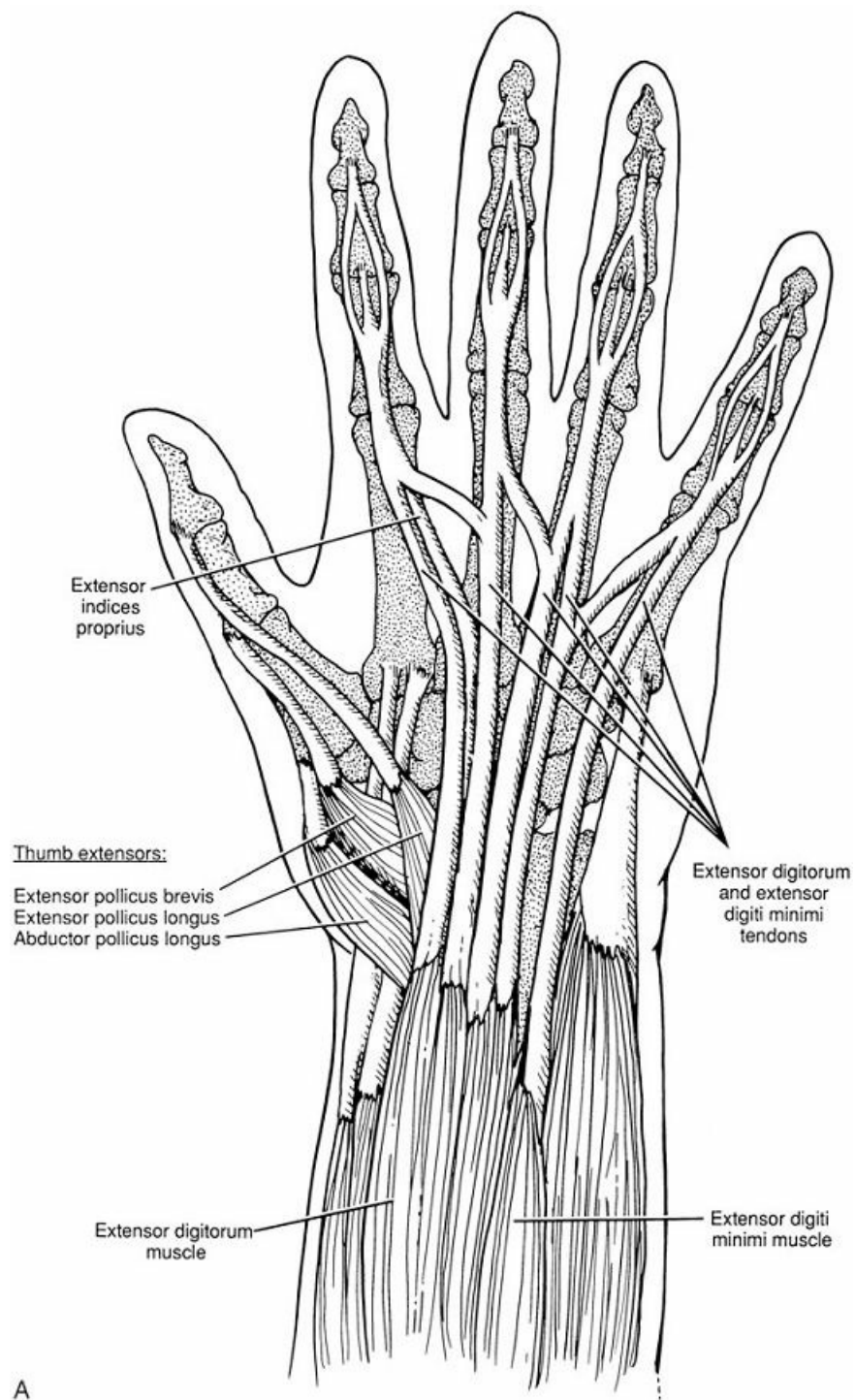

A

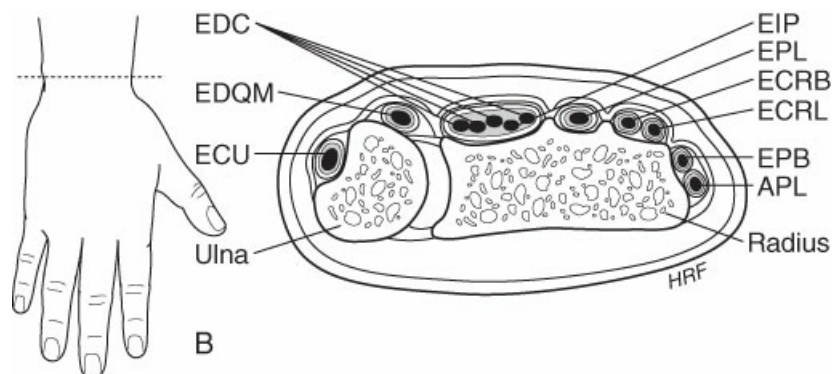

Figure 24-33 A, Anatomy of the extensor tendons to the hand. **B**, Extensor compartments at the wrist. The six compartments contain the extensor carpi radialis (*ECU*); the extensor digitorum quinti minimi (*EDQM*); the extensor digitorum communis (*EDC*) and extensor indicis proprius (*EIP*); the extensor pollicis longus (*EPL*); the extensor carpi radialis brevis (*ECRB*) and extensor carpi radialis longus (*ECRL*); and the extensor pollicis brevis (*EPB*) and abductor pollicis longus (*APL*). (From Lawrence PF. *Essentials of Surgical Specialties*. 3rd ed. Philadelphia, PA: Lippincott Williams & Wilkins; 2007.)

Examination of the extensor function of the hand involves observation of extension, with or without resistance, of each of these elements. Because independent extension of the index and small fingers is provided, these digits must be evaluated both separately and as a unit with the long and ring fingers.

Thumb extension is also provided by extrinsic and intrinsic muscles. The extensor pollicis brevis and extensor pollicis longus are extrinsic muscles located within the forearm. They give rise to tendons that insert on the bases of the proximal and distal phalanges, respectively. These muscles provide extension at the MCP and IP joints of the thumb. The abductor pollicis, an intrinsic muscle of the hand, is innervated by the ulnar nerve and has tendinous insertions onto the extensor apparatus of the thumb. In this way, thumb IP extension is assisted by the intrinsic muscles. Thumb extension is also assisted by abduction of the thumb by the abductor pollicis longus, which crosses the wrist to insert on the thumb metacarpal. The area between the tendons of the extensor pollicis longus and the abductor pollicis longus on the radial aspect of the wrist is known as the “anatomic snuff box.”

The extensor tendons of the wrist and fingers are arranged in specific anatomic compartments on the dorsal surface of the wrist (Figure 24-33B). Each compartment is a separate tunnel enclosed in a tough fibrous capsule through which the extensor tendons travel.

Thumb Opposition

Opposition of the thumb is the movement that allows the thumb to be approximated successively to the tip of each of the fingers. Specifically, the movement is described by radial extension, palmar abduction, and IP joint flexion. Thumb opposition, a unique ability of the hands, is provided by the muscles of the thenar eminence (opponens pollicis, flexor pollicis brevis, and abductor pollicis brevis). Opposition is assisted by flexion of the thumb IP joint, which is provided by the flexor pollicis longus, an extrinsic flexor whose tendon travels through the carpal tunnel and inserts on the base of the distal phalanx.

Bony Anatomy

The skeleton of the hand consists of 27 bones. It can be divided into three segments: phalanges, metacarpals, and carpal bones (Figure 24-34). The fingers each have three phalanges; the thumb has two. The five proximal phalanges all articulate with their respective metacarpals. The metacarpals articulate with the carpal bones, which as a unit form the wrist joint. This joint articulates with the radial head. The carpal bones are arranged in two rows. The proximal row includes the scaphoid, lunate, triquetrum, and pisiform. The distal row includes the trapezium, trapezoid, capitate, and hamate. The wrist bones are interconnected through a complex of ligaments that also reinforce the articulations with the radius and ulna.

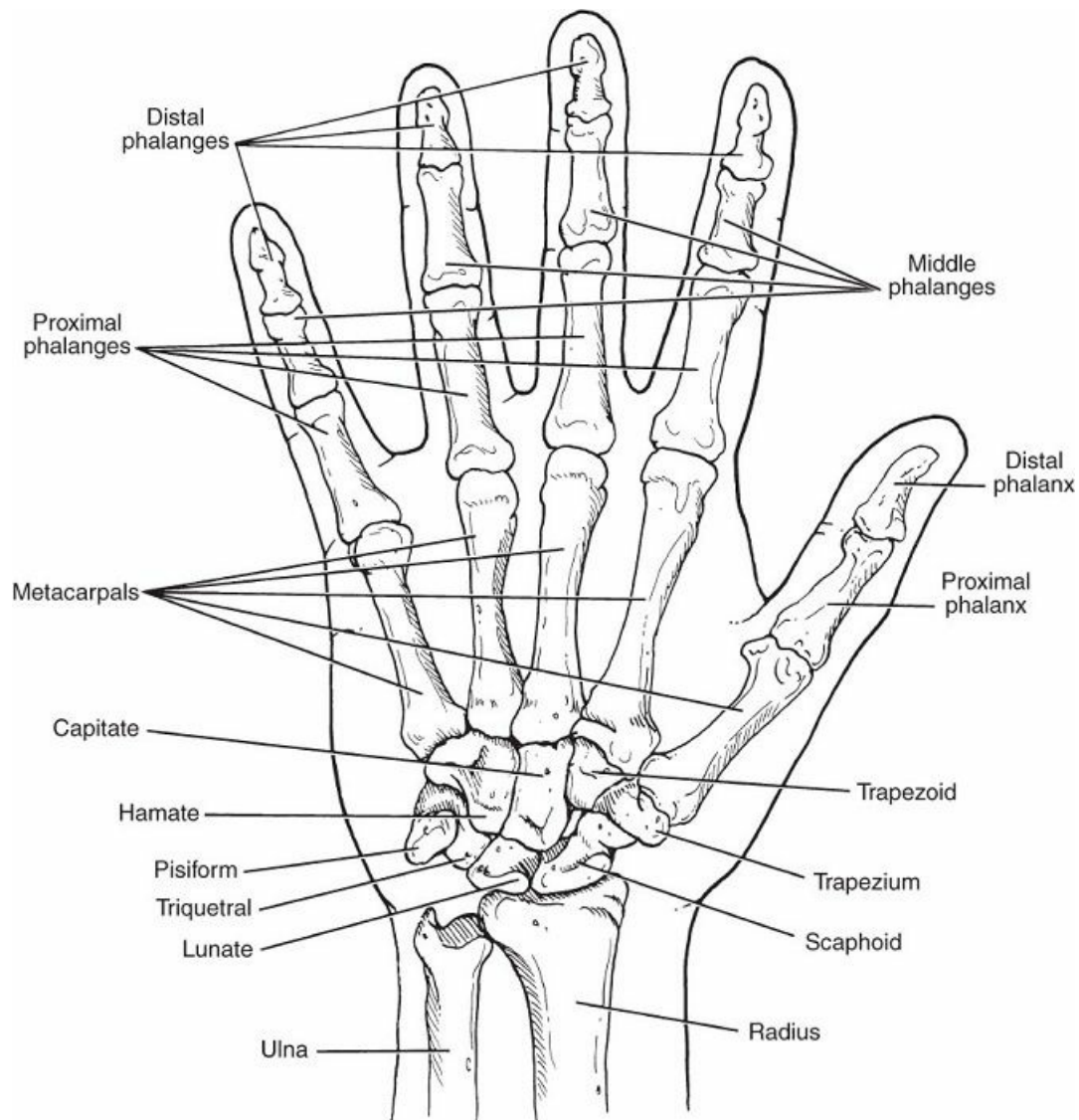

Figure 24-34 Skeletal anatomy of the hand. (From Lawrence PF. *Essentials of Surgical Specialties*. 3rd ed. Philadelphia, PA: Lippincott Williams & Wilkins; 2007.)

Vascular Anatomy

Both the radial and the ulnar arteries contribute to the blood supply of the hand (Figure 24-35A). Usually, the ulnar artery is dominant. Together, these arteries form two arches, or arcades, within the hand. The common digital arteries arise from these arcades. Each common digital artery gives off “proper” digital arteries. The proper digital vessels travel along the radial and ulnar sides of the digits, and their respective digital nerves form neurovascular bundles. The integrity of the digital vessels may be checked by observing capillary refill in the fingers. The radial and ulnar arteries and their vascular arcades are examined with **Allen’s test** (Figure 24-35B). In this test, the radial and ulnar arteries are compressed at the wrist. The patient is asked to open and close the fist several times, thus exsanguinating the hand and leaving the skin blanched. The fingers are held extended while the radial artery is released from compression. If the radial artery is patent, with good collateral flow to the ulnar artery, the palm and all five digits turn pink. Arterial compression and exsanguination are repeated, but this time, the ulnar artery is released. If the ulnar artery is patent, with good collateral flow into

the radial artery, the hand and all five digits turn pink. If vascular integrity is still uncertain, Doppler examination may be helpful.



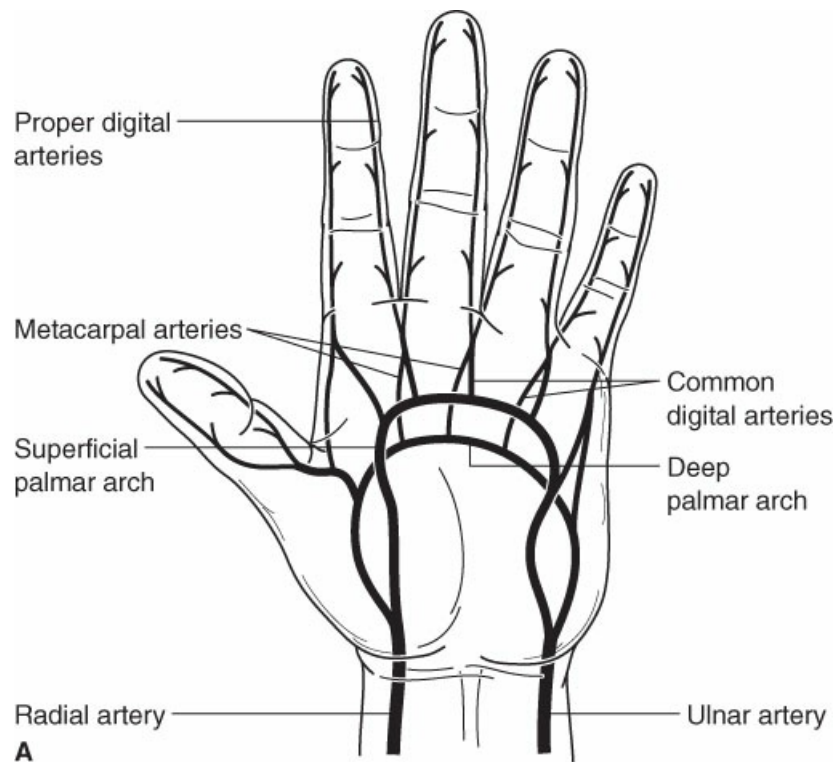

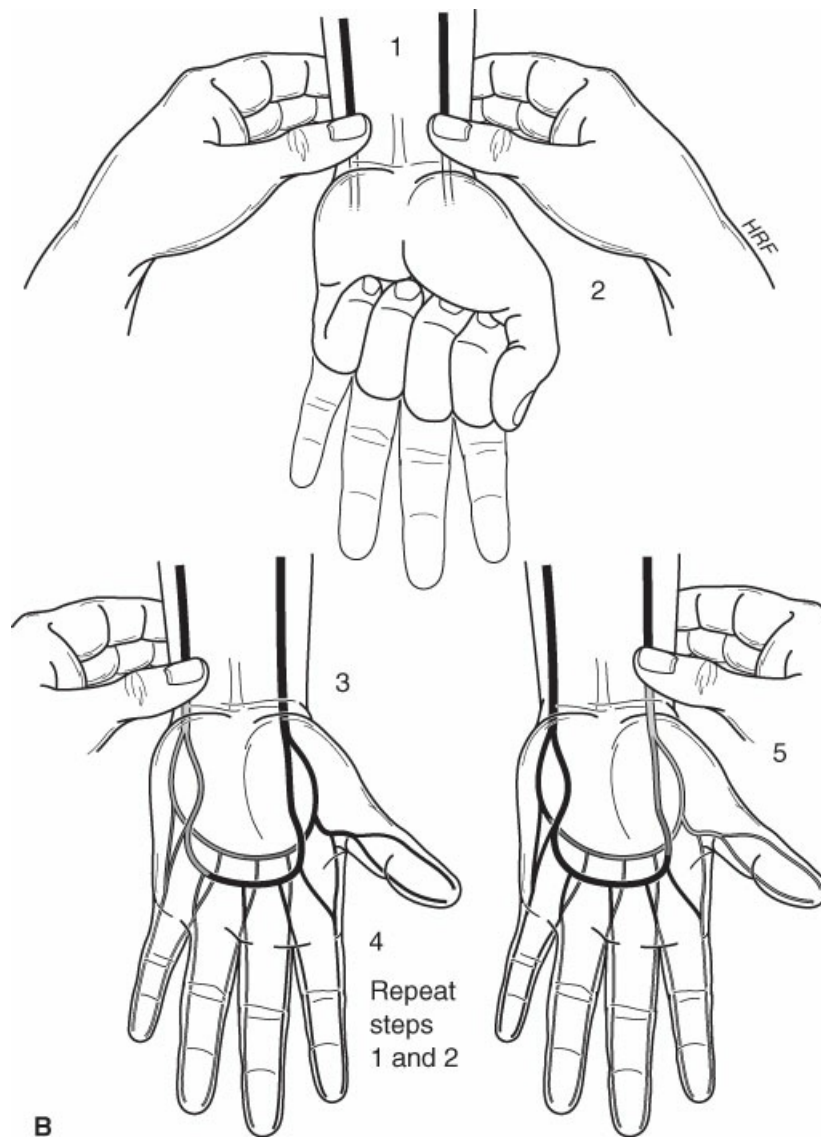

Figure 24-35 A, Vascular anatomy of the hand. B, Allen's test for vascular patency. (From Lawrence PF. *Essentials of Surgical Specialties*. 3rd ed. Philadelphia, PA: Lippincott Williams & Wilkins; 2007.)

Diagnosis of Hand Injuries

Because of the complex anatomy and function of the hand and the potentially severe consequences of hand injuries, most significant injuries should be treated by a hand specialist. However, the nonspecialist may be the first person to encounter these injuries and thus must be able to evaluate, initially treat, and, if appropriate, refer these patients for specialty consultation.

Evaluation of the hand begins with a proper history. The time and mechanism of injury and the environment in which the injury occurred are of paramount importance, particularly with open wounds. The patient's overall medical condition, allergies, medications, tetanus immunization status, and previous injuries are also documented. The patient's hand dominance, occupation, and avocations play an important role in therapeutic decision making. They should be noted and communicated to the hand specialist.

Before the hand is examined in detail, its vascular integrity is evaluated, so that if revascularization is needed, the patient can be referred immediately. Bleeding is controlled with direct pressure alone. Bleeding

vessels are not clamped because of the risk of damaging accompanying nerves or further damaging repairable vessels. A pneumatic tourniquet is used only in extreme cases. The nail bed of each digit is examined for capillary refill, and the wrist and forearm are checked for pulse. Doppler examination can be used to confirm the patency of the ulnar and radial arteries, palmar arch, and digital arteries. If major portions of the hand appear ischemic, plans are made to transfer the patient to a replantation center with microvascular capabilities or to the operating room.

A careful examination of all motor and sensory units is performed. The distribution of each major sensory nerve should be tested and recorded. Each flexor and extensor tendon should be individually examined, as previously outlined. When fractures are suspected, appropriate radiographs are obtained. Complex injuries that involve multiple tendons and nerves can be simply and well delineated with a thorough examination. Careful documentation of these injuries is required.

During the initial evaluation of the hand, fractures should be suspected and diagnosed. Inspection of the hand is often diagnostic when localized swelling, angulation, or rotational deformity is seen. Tenderness to palpation over the fracture site is the rule. In addition, there may be limitation of motion of the involved finger. A survey x-ray of the entire hand should be obtained, followed by anterior–posterior and lateral x-rays of the affected part. If suspected fractures are not well visualized, oblique views may be obtained.

Treatment of Hand Injuries

Soft Tissue Injuries

Open wounds of the hand should be copiously irrigated with a physiologic solution. For highly contaminated wounds, multiple liters of saline irrigation may be required. If no sensory or motor injuries are present, these wounds are simply closed in a sterile manner. Antibiotics are recommended for contaminated wounds or for open wounds with underlying bone, joint, or tendon injuries. Tetanus immunization status must be ascertained.

A lacerated nerve requires microscopic repair in the operating room. This type of injury does not require immediate repair if it is not convenient; it can be delayed for several days.

Flexor tendon injuries must also be repaired in the operating room. These injuries can be classified according to zone (Figure 24-36). Injuries within zone II (no man's land) can be the most difficult to manage. The deep and superficial flexor tendons run within the flexor sheath in this location. Once they are repaired, adhesions may form and restrict normal motion. A flexor tendon laceration can be repaired immediately or within several days. Simple skin closure and referral for repair within a few days is acceptable management of these injuries.

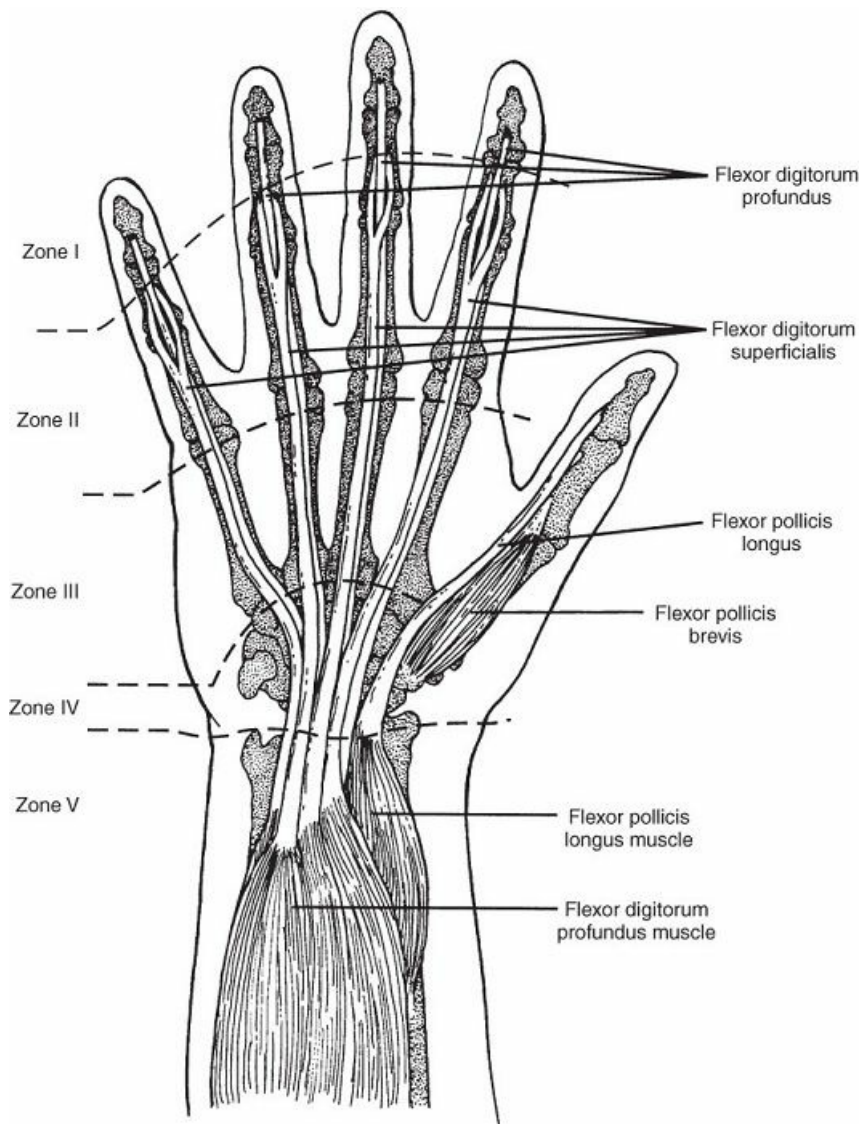

Figure 24-36 Zones of flexor tendon injuries. (From Lawrence PF: *Essentials of Surgical Specialties*. 3rd ed. Philadelphia, PA: Lippincott Williams & Wilkins; 2007.)

Many extensor tendon injuries can be repaired in the emergency room at the discretion of the hand surgeon. Injuries to the extensor tendon overlying the DIP joint cause **mallet finger** (loss of active extension through the DIP; Figure 24-37A). Injuries to the central portion of the extensor mechanism at the PIP joint produce a boutonnière deformity (PIP flexion with DIP hyperextension; Figure 24-37B). Laceration of the extensor tendon in the hand prevents extension of the finger (Figure 24-37C).

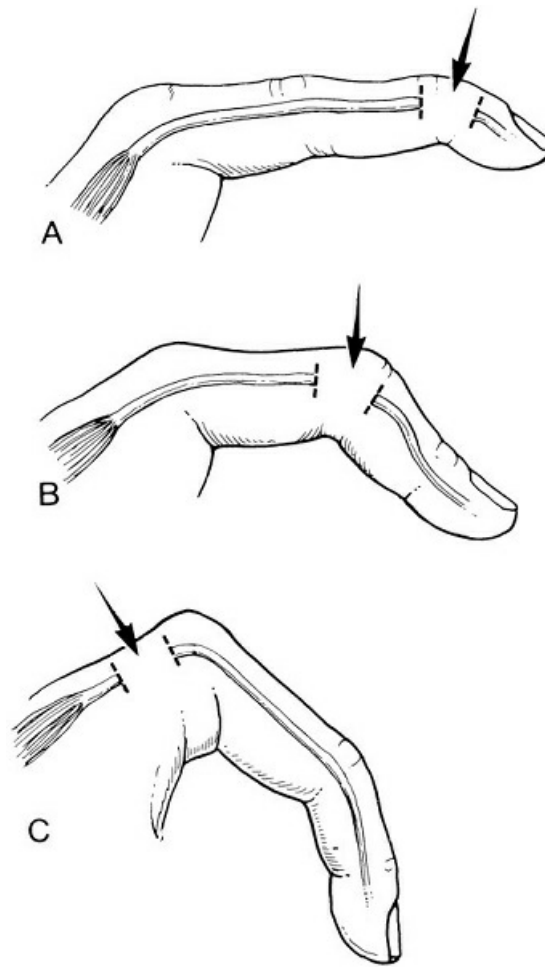

Figure 24-37 Extensor tendon injuries. **A**, Mallet finger deformity caused by a laceration of the extensor tendon at or just proximal to the distal interphalangeal joint. **B**, Boutonnière deformity caused by a laceration of the central slip of the extensor apparatus at or just proximal to the proximal interphalangeal joint. **C**, Extensor tendon laceration proximal to the metacarpophalangeal joint. (From Lawrence PF. *Essentials of Surgical Specialties*. 3rd ed. Philadelphia, PA: Lippincott Williams & Wilkins; 2007.)

Fractures of the Hand

Fractures of the hand are a common component of injury. The goal of treatment is proper reduction of the fracture and maintenance of the reduction with splinting, casting, or fixation (either internal or external). To achieve as near-normal function as possible, anatomic reduction of all fractures is ideal. In some fractures, minor discrepancy in final bone alignment can be tolerated. Because of the complexity of the hand and its fractures, nearly all fractures require the consultation of a hand surgeon.

Closed fractures are usually treated electively as the localized swelling allows. Proper splinting until fixation reduces patient discomfort and swelling. All open fractures should be treated acutely as the patient's overall condition allows. With the exception of very minor fractures and those treated with casting alone, all definitive reduction and fixation should be done in the operating room. Although an in-depth discussion of specific hand fractures is beyond the scope of this chapter, a few types are discussed here.

Probably the most common fracture is that of the end of the distal phalanx, or distal tuft. Because the fracture occurs distal to the insertion of the extensor and flexor tendons, precise anatomic reduction is not

required. These fractures can be easily treated with splints for 2 to 3 weeks, usually without complications. Seriously crushed tips may require some molding during splinting to achieve the best result, and associated nail bed injuries require careful repair under loupe magnification. If the fracture involves the DIP joint space or any tendinous insertion, referral should be sought.

Fractures of the middle and proximal phalanges are also common. Stable fractures can be treated with splints or “buddy taping,” whereby the injured finger is taped to an adjacent finger that functions as a splint. Unstable, comminuted, or spiral fractures and those that involve the joint space may require more complex fixation.

Fractures through the head or neck of the metacarpals often result from altercations. A **boxer’s fracture** is a fracture through the fourth or fifth metacarpal neck, usually as a result of a blow to another object (e.g., an opponent’s chin) (Figure 24-38). Angulation or rotational deformity is often seen. Although 20 to 30° of volar angulation of the fourth and fifth metacarpals may be acceptable, little or no angulation of the other metacarpals is acceptable. Likewise, rotational deformity is unacceptable because it interferes with normal motion. Boxer’s fractures and other stable, nondisplaced metacarpal fractures may be treated with casting alone, but most others require additional methods of fixation.



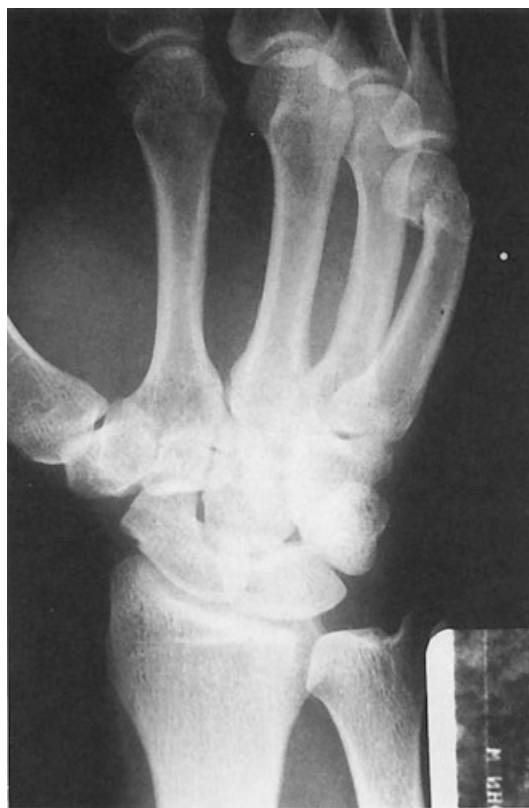

Figure 24-38 Boxer’s fracture. (From Lawrence PF. *Essentials of Surgical Specialties*. 3rd ed. Philadelphia, PA: Lippincott Williams & Wilkins; 2007.)

Fractures of the scaphoid usually occur after a fall on the outstretched hand. This history and tenderness over the anatomic snuff box are key to making the diagnosis. Although initial radiographs may not show a fracture, repeat films in 1 to 3 weeks may. Because of the problems with nonunion in improperly treated scaphoid fractures, patients who are suspected of having such injuries, but whose initial x-rays are negative,

should be casted and treated as though they have this fracture. Repeat x-rays are obtained 2 weeks later. Avascular necrosis is a common complication of the fractured scaphoid. This issue is further addressed in Chapter 28.

Splinting of the injured hand is important and deserves special note. Prolonged splinting in an inappropriate position may cause joint stiffness, shortening of musculotendinous and ligamentous units, and ultimate loss of some function. Although certain fractures or tendon injuries may require splinting in different positions, most injured hands should be splinted in the “safe” position to preserve function (Figure 24-39). In this position, the wrist is in 20 to 30° of extension, the MCP joints are flexed at 80 to 90°, and the IP joints are straight or nearly so. The thumb is held in palmar abduction. Splints to maintain this position are usually placed on the volar surface of the hand, wrist, and forearm.

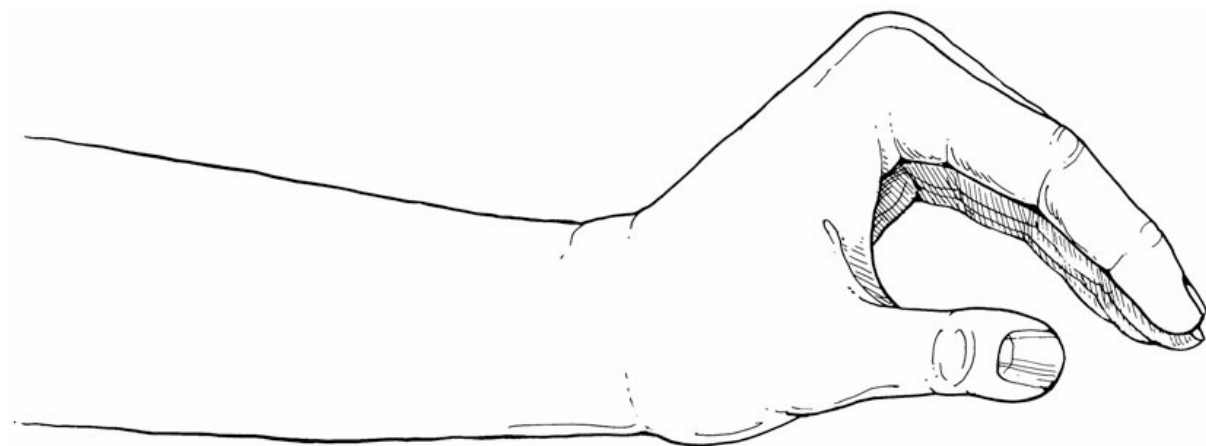

Figure 24-39 Safe position for immobilization of the hand. (From Lawrence PF. *Essentials of Surgical Specialties*. 3rd ed. Philadelphia, PA: Lippincott Williams & Wilkins; 2007.)

Special Injuries

Fingertip Injuries

Although fingertip injuries are common, their care can be very complex because of the structure and function of the fingertip. The goals of treatment are to maintain adequate length and normal sensibility. Simple distal skin losses can be treated with dressings alone and allowed to heal by contraction. However, injuries that involve the distal phalanx or nail bed require complex repairs. If the distal amputated part is available, it should be handled gently and cared for properly (see section on “Amputations”).

Amputations

Particular care is given to amputated parts. Digits or significant portions of digits are often amputated in industrial accidents that occur in unsanitary settings. The amputated part should be rinsed with saline to remove debris and gross contamination. The amputated part is then wrapped in moist gauze and placed in a watertight plastic bag. The bag is sealed and placed in a container filled with iced saline. The amputated part should not be allowed to become waterlogged by being placed directly in saline or frozen by being placed directly on ice. X-ray films of the amputated part should be obtained before it is transferred.

Although not all amputated parts can or should be replanted, the ultimate decision regarding replantation

should be made by the replant surgeon. Replantation is always considered in thumb amputations, amputations distal to the PIP joint, multiple-digit amputations, bilateral amputations, hand or hemihand amputation, and in children. Replantation of severely crushed or avulsed parts is usually not indicated, nor is replantation of parts that have undergone warm ischemia for more than 6 to 12 hours.

Thermal Injuries

The thermally injured hand offers a challenge to the initial treating physician. Correct early treatment significantly improves outcome. The burned hand should be cleansed gently with physiologic solution and, if necessary, with mild soap. All foreign material (e.g., burned clothing) should be removed. Blisters should be left intact because they signify a second-degree burn and protect the underlying tissue. When these blisters eventually break on their own, they should be gently debrided. Capillary refill of all burned digits should be checked because circumferential burns can interfere with distal circulation. This interference may take several hours to develop; if it does, escharotomy may be required.

After the hand is cleaned, an antibiotic ointment (e.g., Silvadene) is applied. The hand is placed in a bulky dressing and splinted in the safe position. Therapy consists of daily whirlpool baths, dressing changes, and aggressive range-of-motion exercises to prevent joint contracture. Patients who have significant partial-thickness burns or full-thickness burns that require skin grafting should be referred.

Burns represent a unique form of trauma. The role of the surgeon may involve patient care only for burn reconstruction or from the initial trauma all the way through reconstruction. The burned patient should be approached in the same logical and orderly manner as any other trauma patient at the onset, but a quality understanding of the unique characteristics of burn patients and burn care is critical to the near- and long-term successful treatment of that patient. An excellent review of trauma and burns can be found in Chapters 9 and 10.

Frostbite is a unique form of thermal injury classified as a local injury, and therefore separated from systemic hypothermia. The overall pathophysiology consists of the formation of ice crystals in the tissue fluid, leading to cellular injury. This injury must be recognized early and treated aggressively. Successful treatment is based on rapid tissue rewarming in a 40°F water bath. After this, the normal components of monitoring a burn patient (e.g., ABCs, urine output, monitoring for infection), wound management, and evaluation of tetanus status can be applied. As the pathophysiology of frostbite is associated with vascular thrombosis, tissue plasminogen activator and intravenous (IV) heparin can be administered. Prophylactic oral antibiotic use is controversial. Topical antibiotic should be avoided because it can cause maceration. Depending on the location of the injury and total areas involved, therapy for range-of-motion and strength exercises might be necessary.

Hand Infections

The complex structure of the hand offers multiple sites for infection. Although superficial cellulitis and subcutaneous abscesses can occur in the hand as in other locations, some infections are peculiar to the hand. Such infections can occur within the lateral nail bed (**paronychia**), at the finger pulp (**felon**), in the tendon sheaths (**tenosynovitis**), and in the deeper structures of the hand (deep-space infections). Human bites to the hand are a common infectious problem. The successful management of hand infections depends on knowledge of both hand anatomy and the specific treatment of each infection.

In the hand, infection usually progresses rapidly. Without prompt diagnosis and treatment, the infection can spread quickly along fascial planes, causing damage to adjacent structures. In addition, this rapid spread can lead to massive tissue necrosis, which may require amputation of the extremity. At a minimum, it can result in a stiff, nonfunctional extremity. The treatment of suppurative infections of the hand is based on adequate surgical drainage. Although systemic symptoms may be present, signs and symptoms are usually localized to the hand. Serious infections of the hand are usually treated in the operating room under regional or general anesthesia, with tourniquet control. Appropriate aerobic and anaerobic cultures are taken. After adequate surgical drainage, the hand is immobilized in the protective splinted position and elevated. Antibiotics are routinely administered (usually a first-generation cephalosporin or a penicillinase-resistant antibiotic). After surgical drainage, the hand is reevaluated frequently, and antibiotics are adjusted according to intraoperative culture results. Further extension of the infection is possible, and adequate drainage should be verified by progressive resolution of pain and swelling.

Paronychia

Paronychia, an infection of the lateral nail fold, usually presents as a small collection of purulent material at the side of the nail. If seen early, it is properly treated by elevating the skin over the nail or excising a small lateral, longitudinal portion of the nail to drain the purulent material (Figure 24-40). More advanced infection may require incision within the nail fold for drainage. This procedure is followed by soaking the finger in warm water several times a day. Chronic paronychia suggests secondary colonization with more complex organisms. Antibiotic treatment for chronic paronychia should await results of cultures. Fungal nail infections or herpetic infection (herpetic whitlow) may be confused with chronic paronychia. Proper diagnosis is vital, because operating on a fungal or herpetic infection may worsen the condition by allowing secondary bacterial infection and delayed wound healing.

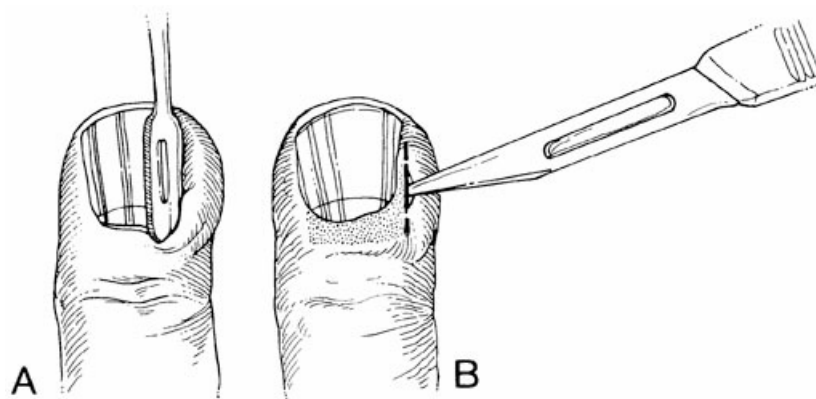

Figure 24-40 Treatment of paronychia. A, Elevation of the nail fold. B, Placement of an incision. (From Lawrence PF. *Essentials of Surgical Specialties*. 3rd ed. Philadelphia, PA: Lippincott Williams & Wilkins; 2007.)

Felon

A felon, a purulent infection of the pad of the finger, is usually extremely painful. Fibrous septa within the tip of the finger allow a significant amount of pressure when only a minimal amount of purulent material is

present. This condition also increases local tissue pressure to the point of interrupting capillary flow, which can produce ischemia and necrosis. The felon can be drained by various methods (Figure 24-41). If skin necrosis is present, the incision can be made over it, or the incision can be made at a point of maximum tenderness. Alternatively, it is drained through a small stab incision laterally on the noncontact side of digit pad (e.g., radial side of the thumb, ulnar side of the fingers). In draining a felon, it is important to adequately disrupt the fibrous septa to provide enough drainage.

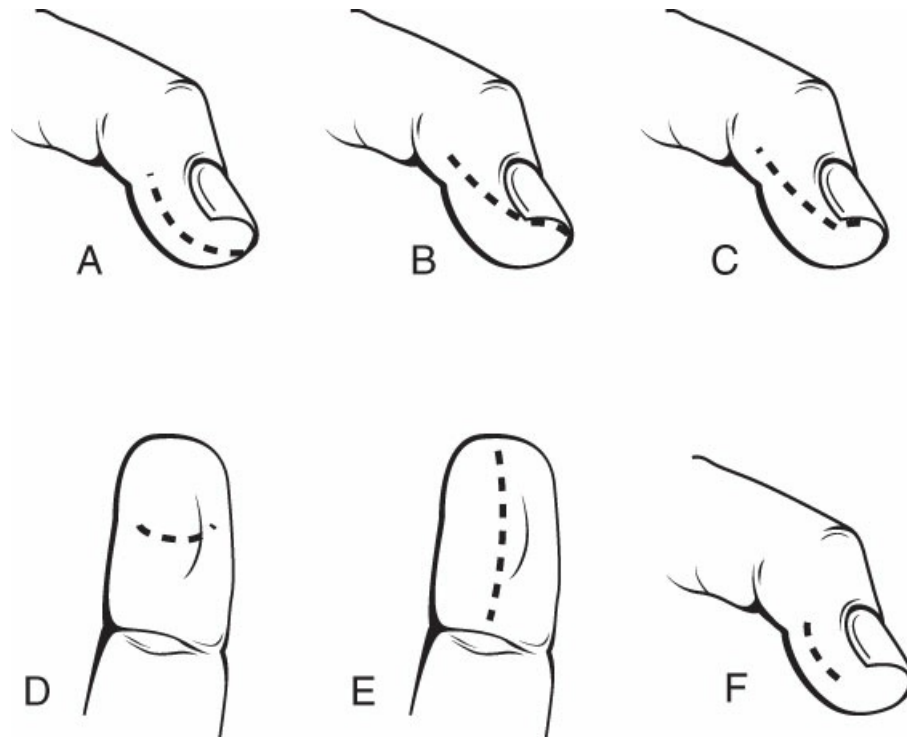

Figure 24-41 Drainage approaches for a felon. A-C, “Hockey stick” or J incision around the tip of the finger. D, Transverse incision across the pulp of the finger. E, Longitudinal incision down the center of the finger pad. F, Incision on the lateral aspect of the finger. (From Lawrence PF. *Essentials of Surgical Specialties*. 3rd ed. Philadelphia, PA: Lippincott Williams & Wilkins; 2007.)

Tenosynovitis

Tenosynovitis is a painful inflammation of the tendon sheath. Suppurative tenosynovitis is usually caused by a puncture wound over the volar aspect of the hand. It can also develop from the extension of a felon (Figure 24-42). Diagnosis is usually made by observing four signs (**Kanavel’s signs**): (a) finger held in slight flexion, (b) fusiform swelling of the finger, (c) tenderness over the tendon sheath, and (d) pain on passive extension. The fourth sign is usually the key to diagnosis.

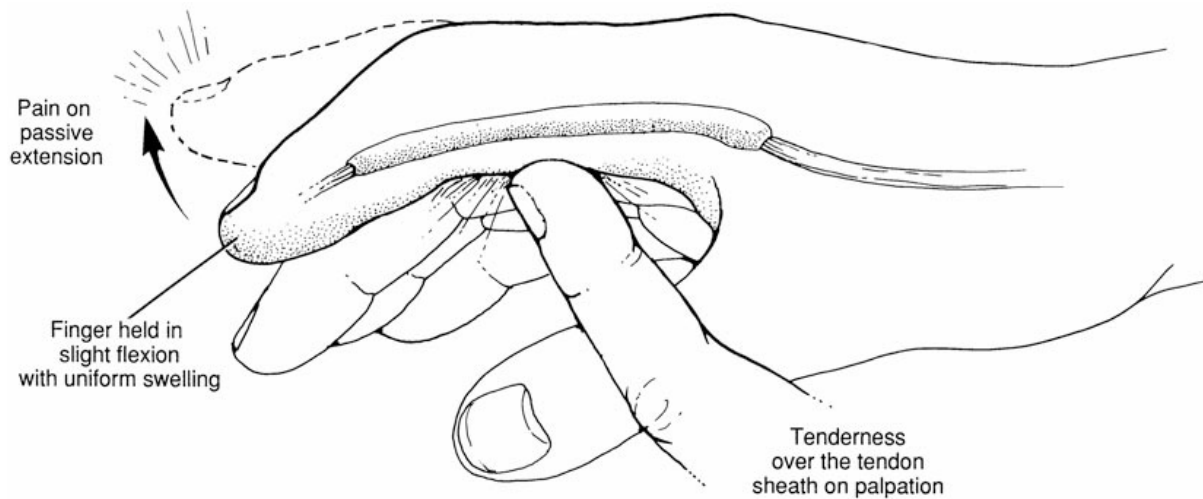

Figure 24-42 Flexor tenosynovitis. The diagnosis is made by Kanavel's four signs: the finger held in slight flexion, fusiform swelling of the finger, tenderness over the tendon sheath, and pain on passive extension. (From Lawrence PF. *Essentials of Surgical Specialties*. 3rd ed. Philadelphia, PA: Lippincott Williams & Wilkins; 2007.)

Prompt and appropriate treatment is required to prevent complications. Some very early infections can be treated with IV antibiotics, elevation, and immobilization. However, for more advanced infections or when the initial symptoms fail to improve after 24 hours with the above-mentioned treatment, surgical drainage of the tendon sheath is carried out in the operating room by a hand surgeon.

Deep-Space Infections

Infection of the deep spaces of the hand or thenar eminence can also occur. Patients usually have pain and swelling. Although the primary problem may be in a volar location, more dorsal swelling is almost always present. Treatment is surgical drainage of the affected spaces. The complexity of the anatomy of the deep spaces of the hand complicates their drainage. Referral to a hand surgeon is usually necessary. Deep-space infections of the hand initially involve specific sites (e.g., thenar, hypothenar, midpalmar, parona's space). Infections are typically caused by a penetrating injury, but the actual presence of a foreign body on radiographs is rare. Clinical examination is considered the hallmark of diagnosis. The space involved will generally show signs such as a loss of palmar concavity (mid-palmar space) or a wide abduction of the thumb and difficulty with opposition (thenar space). Urgent surgical intervention is required to provide adequate treatment of the infection, and frequently, postoperative therapy is necessary to maintain range of motion and strength.

Human Bites

Human bites to the hand can produce devastating complications because of the degree of wound contamination from human saliva. The diagnosis is often complicated by an inaccurate or misleading history given by the patient. Lacerations overlying the dorsal MCP joint (knuckle) should always be suspected of being a "fight bite" (Figure 24-43). The patient's hand must be examined in a clenched position to avoid missing deeper wounds. Lacerations from human bites should never be closed, but must be left open to drain. Patients are admitted for 24 to 48 hours of IV antibiotics, with the hand elevated and immobilized. Bites that are not treated within 24 hours require longer hospitalization and more complex treatment. Those that are

properly treated within 24 hours virtually always have a favorable outcome.



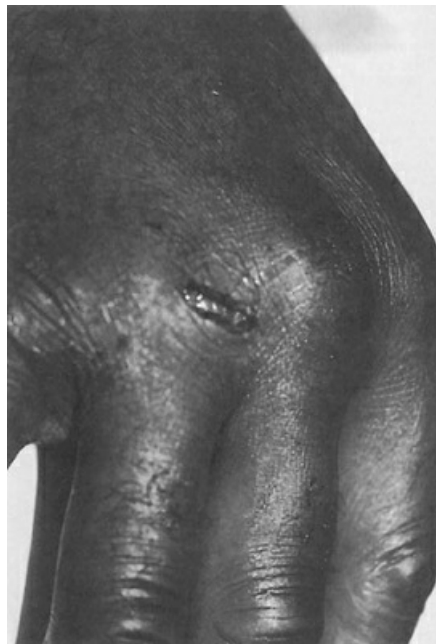

Figure 24-43 Human bite to the metacarpophalangeal joint. This is the typical appearance of a “fight bite.” (From Lawrence PF. *Essentials of Surgical Specialties*. 3rd ed. Philadelphia, PA: Lippincott Williams & Wilkins; 2007.)

Tumors of the Hand

Benign Tumors

Ganglion Cyst

The most common soft tissue mass of the hand is a **ganglion cyst**. These cysts occur in several anatomic locations. The ganglion is an outpouching of the synovium, usually of a joint or tendinous structure. The most common location is on the dorsal radial aspect of the wrist, where the cyst originates from the ligament joining the scaphoid and lunate bones. These cysts may also occur on the volar radial area of the wrist or along the palmar surface of the hand or finger overlying the flexor tendon sheath. A ganglion cyst presents as a mobile mass that transilluminates. Symptomatic ganglion cysts are surgically removed. Untreated, they tend to increase in size slowly but progressively. Other methods of treatment (e.g., digital rupture, aspiration, injection with steroids or sclerosing materials) are usually ineffective.

Mucous Cyst

A mucous cyst is not a true cyst, but a ganglion arising from the dorsum of the finger overlying the DIP joint. These often present in older females and are usually associated with degenerative changes in the DIP joint. Surgical resection is complicated by the need to excise the cyst, usually with some overlying skin and underlying osteophytes. Small skin grafts or skin flaps may be required for closure.

Giant Cell Tumor

Another soft tissue tumor that occurs in the wrist or finger is the giant cell tumor (xanthoma). This slowly

growing, yellow-brown tumor invades surrounding structures. It has a high recurrence rate after resection because of satellite lesions. Surgical excision is carefully performed under low-power magnification.

Malignant Tumors

Squamous and basal cell carcinomas of the skin are relatively common in the hands. They are usually caused by aging and sun exposure. As in other parts of the body, treatment is with wide local excision followed by soft tissue reconstruction. Malignant melanoma may be present under the nail bed, and the nails should be carefully examined. Melanomas in the hand are managed with wide local excision or amputation.

Other Conditions That Require Surgery

Arthritis

Some common problems with the hands involve either degenerative or rheumatoid arthritis. These conditions are extremely debilitating and may cause permanent disability. The primary treatment of both diseases is medical. Surgical treatment is reserved for maintaining or restoring functional ability. In many patients, improvement is provided by early surgical intervention for joint reconstruction, muscle and tendon rebalancing, and synovectomy.

Dupuytren's Disease

Dupuytren's disease is progressive fibrosis of the palmar fascia of the hand. The etiology of the disease is unclear, but it has a definite hereditary pattern. It usually occurs after 40 years of age, is more common in men (7:1 ratio), and occurs bilaterally in more than 50% of cases. It causes increasing contraction of the fibrous palmar fascia that presents as nodules, cords, and contractures in the hand because of disorganized type III collagen. The natural course is progressive contracture of the hand and inability to fully extend the digits. There is no known medical treatment. However, steroid or collagenase injections have gained popularity because of convenience and patient tolerance. Indications for surgery include limited finger extension (e.g., any PIP joint contracture, >30° MP joint contracture), rapid progression of the disease, and painful nodules. The best surgical results occur when the patient is evaluated early and when surgical resection is performed before the formation of joint abnormalities or fixed joints. At surgery, the involved palmar fascia is removed, and the skin is repaired to alleviate scar contractures. Care must be taken because the neurovascular bundles may be encased in the diseased tissue.

Compression Neuropathy

Although compression neuropathy occurs in many locations of the upper extremity, the most common location is the carpal tunnel. The median nerve is compressed as it passes through the wrist within the carpal tunnel, which is bounded dorsally by the carpal bones and volarly by a tough ligament, the volar carpal ligament. Nine flexor tendons accompany the median nerve through the carpal tunnel (the four tendons of the flexor digitorum superficialis, the four tendons of the flexor digitorum profundus, and the tendon of the flexor pollicis longus). Patients usually have numbness and tingling, particularly at night, within the median nerve sensory distribution of the hand. They may also have difficulty grasping objects. These patients often have occupations that require a large amount of repetitive manual work. Usually, pain and tingling can be reproduced by percussing the median nerve within the carpal tunnel (**Tinel's sign**). In advanced cases, atrophy

of the thenar musculature can occur. Nerve conduction studies usually show delays.

Treatment is directed at relieving the compression and resultant inflammation of the median nerve. In early cases, splinting or alteration of work habits may be helpful. However, these measures usually provide only transient help. Definitive operative treatment involves division of the volar carpal ligament, and occasionally, internal neurolysis of the median nerve. Surgery should not be delayed until thenar atrophy develops because this condition can be permanent.

CONGENITAL DEFECTS

Congenital Defects of the Hand

Congenital defects of the hand can occur alone or in association with multiple other medical syndromes. Early diagnosis allows planned treatment. Common defects include webbed fingers (**syndactyly**) (Figure 24-44) and extra digits (polydactyly). Syndactyly is routinely repaired before the infant is 6 to 12 months of age. Repair should not be delayed past 12 months of age unless other associated medical problems are present. If the two digits fused together are of unequal length (e.g., ring and small fingers, thumb and index finger), progressive contracture and bony angulation will occur as the child grows. Another reason to proceed early with separation is the presence of complex syndactyly in which fusion of adjacent phalanges occurs. This fusion causes significant growth abnormalities if the phalanges are not divided early.



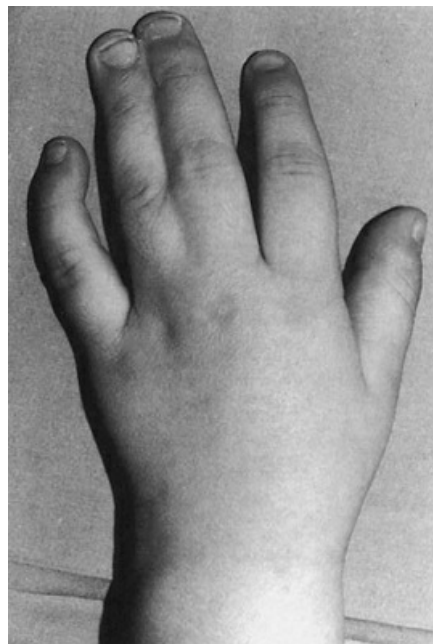

Figure 24-44 Simple syndactyly. (From Lawrence PF. *Essentials of Surgical Specialties*. 3rd ed. Philadelphia, PA: Lippincott Williams & Wilkins; 2007.)

Surgical care of polydactyly usually involves amputation of the extra digits. Amputation should be done only after complete evaluation is made of the functional status and potential of all of the digits. Such an evaluation may require waiting for several months, or even more than a year, until it is evident which digit will be the most functional. Occasionally, combining some elements of one digit with those of the other is

indicated.

Two congenital hand problems require early treatment. One is a constriction ring deformity, in which a band of amniotic tissue forms a tourniquet around a finger or another part of the body (e.g., wrist, leg, toe). The constriction must be at least partially relieved early because it tends to limit circulation. A second defect that benefits from early treatment is the significantly deviated hand (e.g., radial clubhand). Very early splinting prevents increasing angulation and deformity.

Cleft Lip and Palate

The most common developmental anomalies of the face are cleft lip and cleft palate. The incidence of clefts is between 1:600 and 1:1000 live births. A cleft of the left lip and palate is more common in boys and has a hereditary component. A cleft palate alone is seen more often in girls and does not have a hereditary component. The etiology of clefts is not completely understood, but because heredity plays a significant role, many patients are concerned about the risk of clefts in their offspring. If one parent has had a cleft, a child has a 7% chance of having a cleft. This figure increases to 14% if there is already a sibling with a cleft. When two normal parents already have a child with a cleft, a second boy has a 4.5% chance of being born with a cleft.

The lip and palate structures are divided anatomically into prepalatal (primary palate) and palatal (secondary palate) structures. The incisive foramen, located in the midline on the hard palate, just behind the alveolus, divides prepalatal and palatal clefts. The embryology of these clefts is different.

The prepalatal structures form between the 4th and 7th weeks of fetal life and arise from three mesenchymal islands (one central and two lateral). Incomplete migration of these elements can lead to clefts. Prepalatal clefts involve the lip, alveolus, nose, and nasal cartilage. Cleft lips may be unilateral or bilateral, and complete or incomplete. At 7 weeks of gestation, the palatal structures are composed of two palatal shelves that are vertically oriented along the sides of the tongue. As the neck of the fetus straightens, the tongue drops and the palatal shelves rotate upward to become horizontal by the 12th week. Palatal clefts are caused by an incomplete fusion of the palatal shelves. They involve the hard palate, soft palate, and uvula. Various combinations of clefts of the prepalatal and palatal structures are seen.

Treatment of the cleft lip is directed at returning the different lip elements to their normal position to improve appearance and correct such minor functional problems as lisping (Figure 24-45). The timing of cleft lip repair is controversial. Repair is usually begun when the infant is 6 to 12 weeks of age and completed by 6 to 9 months of age. The ideal lip repair will establish symmetrical nostrils, alar bases, natural philtral columns and central dimple, as well as the Cupid's bow and vermilion tubercle. Functionally, the muscular repair will provide normal activity and lip competence. Although multiple cleft lip repairs have been described in the past (e.g., Le Mesurier, Randall-Tennison), the most common unilateral cleft lip reconstruction is the Millard rotation-advancement. This repair advances a mucocutaneous flap from the lateral lip element into the cleft gap to approximate the rotated (inferiorly and into the cleft gap) medial segment.

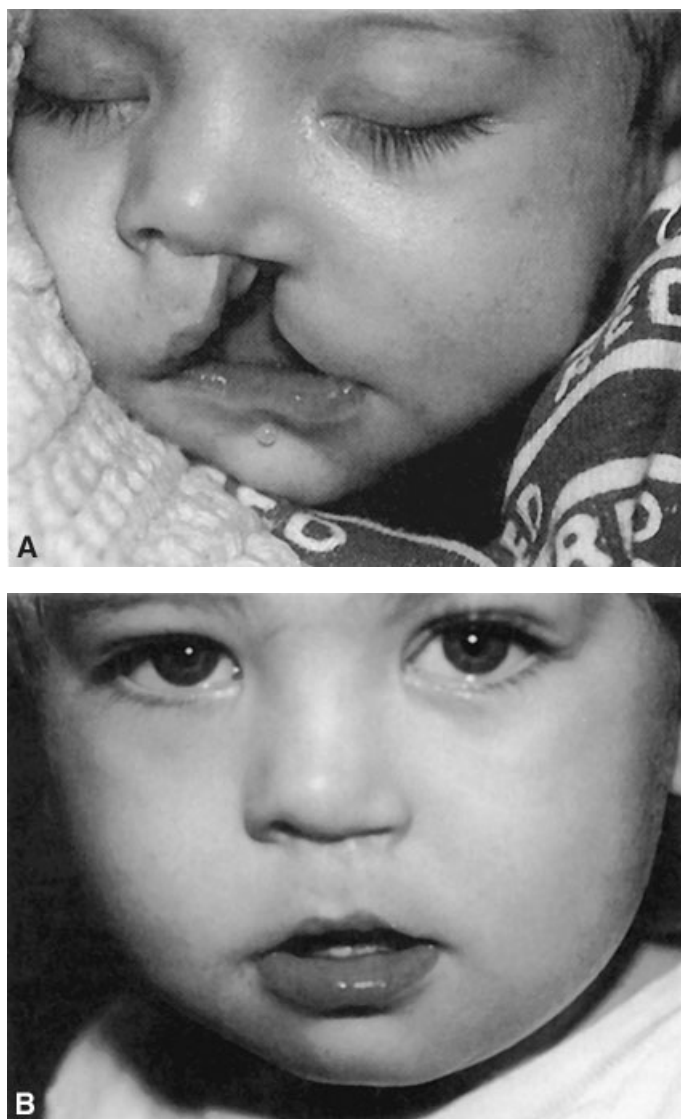

Figure 24-45 A, A 4-week-old child with a complete cleft of the left lip. B, The same child at 2 years of age, after lip repair with a rotation advancement method. (From Lawrence PF. *Essentials of Surgical Specialties*. 3rd ed. Philadelphia, PA: Lippincott Williams & Wilkins; 2007.)

Treatment of the nasal deformity is much more difficult because of the underdevelopment and malposition of the nasal cartilage. The cleft lip nasal deformity may require several revisions that extend into the teenage years. However, primary treatment of the nose at the time of lip repair is now commonly performed and provides either complete correction or significant improvement.

Although cleft lip is repaired primarily for the sake of appearance, cleft palate is repaired to ensure function, specifically, speech. The competent palate (or velum) elevates and meets the posterior pharyngeal wall (creating velopharyngeal closure) during speech and swallowing. The inability to elevate the palate produces abnormal speech, which can range from hypernasal to nearly unintelligible. The various cleft palate repairs are designed to reorient the musculature of the palate, close the cleft, and lengthen the palate. As with the lip, the timing of cleft palate repair varies. Many surgeons now prefer earlier closure (by 6 to 12 months of age) to allow for more normal speech development.

The cleft palate repair options are based primarily on the anatomic defect to be corrected. Because no two

cleft palates are exactly alike, the goal of the cleft palate repair must be the correction of a functional defect. These repairs generally are accepted to include palatal closure alone, palatal closure in concert with palatal lengthening, or either of these with direct palatal muscle reapproximation. The techniques include a V-Y pushback, the von Langenbeck procedure, intravelar veloplasty, or even the double-opposing Z-plasty technique. Future procedures may be indicated to correct speech abnormalities such as a pharyngoplasty or pharyngeal flap.

Because of the abnormal orientation of the palatal musculature around the pharyngeal opening of the eustachian tube, middle ear infections are very common in these patients. Almost all of these children require myringotomy tubes to avoid long-term hearing problems. Another relatively uncommon cleft disorder is Pierre-Robin sequence, in which the palatal cleft is associated with a small or retropositioned mandible and a posteriorly displaced tongue. Emergency treatment may be required to maintain the airway.

A child with a cleft palate may have numerous developmental problems. Therefore, treatment should be conducted by a team of specialists under the direction of the plastic surgeon. The treating specialists should work efficiently to coordinate the integrated protocol of the Parameters of Care Guidelines, as established by the American Cleft Palate Craniofacial Association.

Other Congenital Head and Neck Anomalies

Branchial Cleft Cysts

Many other anomalies are possible within the head and neck area. The most common are variations of the **branchial cleft cyst** or sinus. This anomaly involves an epithelial tract along the *lateral* neck, which is seen along the anterior border of the sternocleidomastoid muscle. The cyst or sinus tract can range from a small blind pouch to a tract that extends completely into the oral cavity. Treatment consists of surgical resection. The timing may vary according to the symptoms.

Thyroglossal Duct Cyst

A **thyroglossal duct cyst** or sinus is an opening or defect in the absolute *midline* of the neck around the hyoid bone. The defect may be either a small blind pouch or a sinus tract that extends into the base of the tongue at the foramen cecum and is noted to move with protrusion of the tongue or deglutition. Occasionally, as in the branchial cleft cyst, infection occurs, and a brief course of antibiotics may be required. However, the definitive treatment is surgical excision. Because a thyroglossal duct cyst routinely goes through the middle of the hyoid bone, adequate resection requires removal of the central portion of the hyoid bone as well as the complete sinus, usually all the way to the base of the tongue.

Congenital Ear Deformities

Another type of congenital deformity is an ear deformity. Although complete absence of the ear (**anotia**) is rare, abnormally forming cartilage (e.g., protruding or prominent ears) and deficient cartilage (**microtia**) are relatively common. Anotia or microtia requires reconstruction of the cartilaginous framework of the ear. A large piece of cartilage is harvested, usually from the patient's rib, and carved to resemble the scaffolding of the ear. The cartilage is implanted and covered with adequate skin. Although the technique is difficult and demanding, in expert hands, it can produce excellent results. The amount of reconstruction depends on the

severity of the defect. Routinely, three to four surgical procedures are required. Microtia repairs can be performed after a child is 6 years old because the ear is almost adult size and adequate rib cartilage is available.

Congenital protruding ears can be treated with molding techniques initiated within the first 72 hours after birth, or are repaired by removing some of the conchal cartilage and plicating the remaining cartilage to the mastoid fascia. Acquired ear deformities, as in partial amputation, can be repaired with techniques similar to those used to reconstruct congenital defects.

ACQUIRED DEFORMITIES

Treatment of acquired soft tissue deformities often requires reconstructive surgery. Several factors are important to a successful reconstruction, beginning with a careful consideration of the etiology of the deformity and the natural history of the disease that produces it. Next, the deformity itself is considered. The amount and type of missing tissue and the function of the tissue are important. Through this evaluation, the patient's reconstructive needs can be understood. Finally, the reconstructive surgeon must choose the most appropriate method of reconstruction, keeping in mind the reconstructive ladder.

In many cases, several reconstructive options are appropriate, or at least possible. A careful, comprehensive discussion of these options with the patient is important because the patient is an important part of the decision-making process. Further, because each patient has different needs, desires, and expectations, it is difficult to follow a "cookbook" approach that always treats certain wounds with specific operations. Each patient must be considered individually to appreciate his or her unique differences and needs.

Postmastectomy Breast Reconstruction

During the last 45 years, major advances have occurred in postmastectomy breast reconstruction. Technical advances include the development of tissue expanders, improvement in breast prostheses, and new methods of flap reconstruction. Psychological considerations have also come to be appreciated. The patient's psychological well-being and recovery may be significantly affected by proper breast reconstruction. As general surgeons have come to understand the methods of breast reconstruction, better collaboration with the reconstructive surgeon has resulted. Surgeons now understand that breast reconstruction can often be begun or completed at the time of mastectomy and that the method chosen must take into account the patient's body habitus, lifestyle, healing capabilities, adjuvant therapy (chemotherapy and radiation), and desires. The skin-sparing mastectomy, which preserves all or most of the breast skin (except the nipple-areola complex and the biopsy site), provides dramatic reconstructive results without compromising on cancer cure. Recently, nipple-sparing mastectomy has been gaining popularity as a breast cancer treatment or prophylactic procedure. In this method, all the glandular breast tissues are removed through inframammary, lateral, or periareolar incision approaches, but the nipple-areolar complex is preserved. This method eliminates the need for nipple reconstruction and is associated with a more natural look following reconstruction. Another recent advancement in breast surgery is the development of oncoplastic reconstruction. Oncoplastic technique involves complete resection of cancer with better margin control while preserving normal breast parenchyma as much as possible. This aims to improve aesthetic outcomes and to reduce patient morbidity. Techniques such as partial mastectomy, local tissue rearrangement, reconstruction by reduction mammoplasty, mastopexy,

and local or regional flaps allow patients who otherwise would have to undergo traditional mastectomy to become eligible for breast-conserving therapy.

Psychological Considerations

Because many options for breast reconstruction are available, adequate time must be spent with the patient to determine how to best suit her needs. All options must be discussed with the patient and the patient's preference must be elicited. When two options are equally appropriate or nearly so, the patient may choose the operation she prefers. The patient should also be counseled about what to expect regarding the operation, recovery, and ultimate aesthetic results. The reconstructed breast often looks as good as or better than the contralateral breast. In other cases, the reconstruction may appear only adequate (especially when the patient is fully clothed) but is superior to an external prosthesis.

Before undertaking breast reconstruction, the surgeon must determine whether the procedure should be performed, what the timing should be, and what method should be used. Although some form of reconstruction is possible for most patients, other patients, because of advanced disease, associated illness, or unrealistic expectations, should be counseled instead about external prostheses. Reconstruction can be immediate, starting with the mastectomy, or delayed, beginning after the mastectomy wound heals. Although a number of factors must be considered, the patient's desires are often the most important.

Reconstruction

Reconstruction of the breast can be divided into reconstruction of the breast mound and reconstruction of the nipple-areola complex. For the breast mound, local tissue with an implant or distant tissue, with or without an implant, may be used. A small or medium implant placed beneath the chest wall skin and the muscles of the chest wall (pectoralis major and serratus anterior) often gives an acceptable breast mound. If enough local tissue is not available to cover the implant chosen, a tissue expander may first be placed. The tissue expander is serially inflated during office visits to create enough soft tissue coverage to accommodate the appropriate permanent implant, which is placed at a second operation.

When local tissue is not available or not preferred, distant tissue can be used. The most common source is the soft tissue of the lower abdominal wall, or transverse rectus abdominis myocutaneous (**TRAM**) flap (Figure 24-46). A transverse paddle of skin and fat from just above the umbilicus down to the pubic hairline can be elevated and supported by the deep superior epigastric vessels that lie within the rectus abdominis muscle. By maintaining the attachment to one or both rectus abdominis muscles, the tissue can be transferred to the chest to create a breast mound. This procedure not only provides the best breast reconstruction aesthetically but also improves the donor site by providing an abdominal lipectomy. Back skin and fat transferred with the underlying latissimus dorsi, supported by the thoracodorsal vessels, may also be used. This flap is exceedingly reliable and can be used when other options are unavailable. It is also used to salvage reconstructions by other methods when difficulties occur. A small breast implant can be placed beneath these flaps to provide the necessary breast mound projection. Free flaps are also used. A TRAM flap can be based on the deep or superficial inferior epigastric vessels and transferred as a free flap with only a small amount of underlying muscle. Newer techniques allow transfer of this abdominal skin with no sacrifice of muscle. The deep inferior epigastric perforator (DIEP) flap has become a popular option for breast reconstruction. Unlike in TRAM flaps, the abdominal skin and subcutaneous fat are taken without sacrificing the rectus abdominis

muscles or rectus sheath fascia. Therefore, the DIEP flap is associated with less postsurgical abdominal wall weakness and a lower chance of abdominal wall hernia development compared with the TRAM flap.



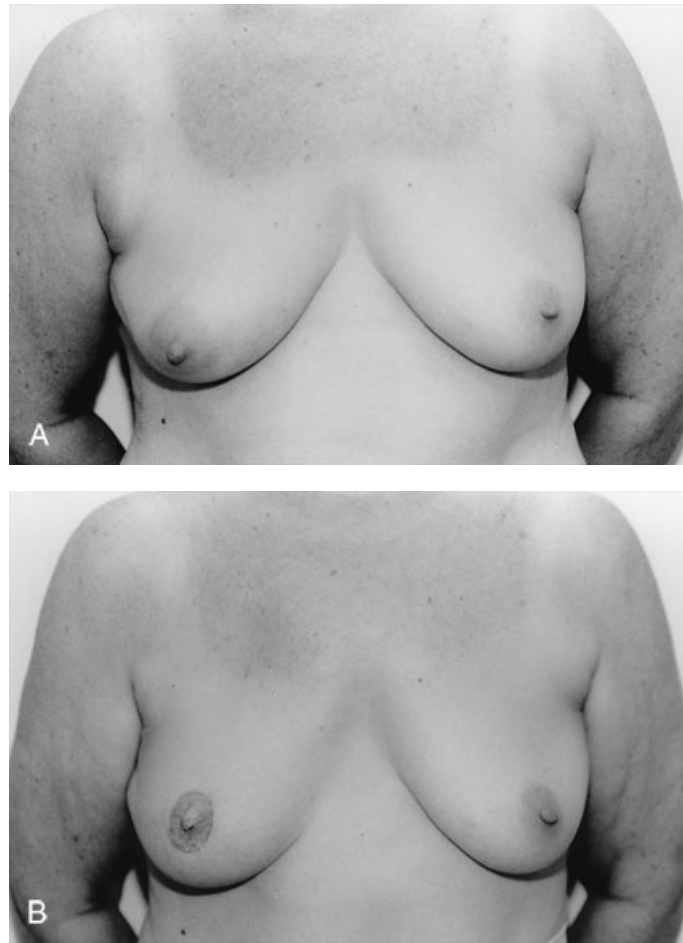

Figure 24-46 A, A woman with biopsy-proven carcinoma of the right breast before mastectomy. B, The result after skin-sparing mastectomy and immediate breast reconstruction with a transverse rectus abdominis myocutaneous flap, followed by nipple and areolar reconstruction. (From Lawrence PF. *Essentials of Surgical Specialties*. 3rd ed. Philadelphia, PA: Lippincott Williams & Wilkins; 2007.)

When the above-mentioned reconstruction options are not available, such as in a patient with a thin abdomen, a history of previous abdominal surgeries, or a plan for future pregnancy, other donor sites can be used. These include the back, the buttocks, and the thigh. For example, the latissimus dorsi myocutaneous flap is commonly used because of its consistent pedicle anatomy and large vessel diameters. Transposition of this flap to the chest provides excellent coverage of mastectomy defects. A tissue expander or an implant can be used with the flap to add more volume. Free flaps with gluteal arteries are also reliable alternatives to soft tissue from the abdomen. Either the superior gluteal artery perforator or the inferior gluteal artery perforator can provide a thick fasciocutaneous flap that is adequate for breast reconstruction. The medial thigh region can also be used as a soft tissue donor site. For example, the transverse upper gracilis, diagonal upper gracilis, and transverse musculocutaneous gracilis have been demonstrated as reliable breast reconstruction options.

Reconstruction of the nipple and areola, which completes breast reconstruction, is chosen by many patients. The nipple is created by a flap of local tissue folded on itself to give adequate projection or by a free

graft from the contralateral nipple, if it is quite large. The areola can then be mimicked by intradermal tattooing to match the color of the normal areola or by a full-thickness graft of the contralateral areola if a breast lift (**mastopexy**) is being performed. The risk of transferring potential cancer cell should be considered with this technique, however. Full-thickness skin grafts from the groin or upper inner thigh can also be used for areolar reconstruction.

Lower Extremity Reconstruction

The soft tissues of the leg often require reconstruction of defects caused by trauma, vascular disease, or diabetes. Trauma is the most common cause for reconstruction. High-energy blunt trauma (e.g., motor vehicle accident, crush injury, fall) is the most complex to repair. Wounds can involve the skin, bone, and vasculature of the leg. Loss of soft tissue causes exposure of fracture sites, orthopedic hardware, or vascular reconstruction, allowing infection. The infection can cause loss of fixation, disruption of vascular anastomoses, or osteomyelitis. Compartment syndrome can occur as a complication from lower extremity trauma. This typically presents with the six Ps (pain out of proportion, pressure, paresthesia, paralysis, pallor, and pulselessness). Any of these complications may cause loss of the extremity.

Trauma

Because of the complex nature of traumatic wounds, a team approach that involves trauma, vascular, orthopedic, and plastic surgeons is used. The first priority is survival of the patient. Next, the viability of the leg must be ensured, with vascular reconstruction undertaken as necessary. Bony fixation or stabilization is achieved to ensure adequate limb length, proper orientation, and a stable skeletal platform for soft tissue reconstruction. Afterward, all efforts are directed at achieving adequate soft tissue coverage of open wounds and exposed fracture sites. Open fractures of the leg present the most challenging reconstruction problems. Some wounds can be managed with skin grafts, skin flaps, or fasciocutaneous flaps, but muscle flaps are usually required. These flaps can cover large areas of exposed bone, obliterate dead space, and provide a rich vascular coverage of exposed fracture sites to aid in bone healing.

In terms of available muscle coverage, the leg is divided into proximal, middle, and distal thirds. Wounds of the proximal third are usually reconstructed with the medial or lateral gastrocnemius muscles, usually covered by a skin graft. Likewise, the middle third of the leg is the domain of the soleus muscle flap. Because of the lack of local muscle flaps in the distal third of the leg, free muscle transfers are usually required (see Figure 24-15). Free flaps may also be required for more proximal reconstruction when local muscles are unusable because of trauma.

Systemic Disease

When systemic disease causes defects (usually ulcers) in the soft tissues of the leg, the underlying disease must first be treated. Ischemic limbs should be revascularized. When venous or lymphatic insufficiency is the underlying cause, patients should be put to bed with their extremities elevated. In addition to treatment of the underlying disease, infection should be treated and appropriate wound care administered. Wounds that result from these diseases can usually be reconstructed with skin grafts. Prolonged bed rest, elevation, and occasionally adjuncts (e.g., hyperbaric oxygen, pharmacologic agents, growth factors) are necessary. In other

cases, more complex reconstructive methods are needed.

Pressure Sore Reconstruction

Pressure sores are caused by irreversible tissue damage that occurs if a patient—because of paralysis and insensitivity, debilitation, or disease—lies in a given position for more than 2 hours. Traditionally, the pressure required to induce these changes over this time frame is 30 mm Hg. Patients with spinal cord injuries are the most susceptible because of their insensitivity in areas of pressure. These patients cannot feel pain caused by the evolving pressure-related wound or injury. Pressure sores can develop in any location, but they usually develop over a bony prominence. They are most commonly located in the regions of the ischial tuberosities, sacrum, and trochanter. Less commonly, they are found at the elbows, heels, and occiput. The muscle and subcutaneous tissues are most susceptible to pressure damage and are closest to the bony prominences. Most sores are larger at their base than at their visible surface, assuming the shape of an inverted cone.

Pressure sores are graded by severity: grade 1 has skin redness only; grade 2 involves the skin and subcutaneous tissue; grade 3 involves the skin, subcutaneous tissue, and muscle; and grade 4 involves the skin, subcutaneous tissue, muscle, and bone.

Pressure sores add significant cost and complexity to patient care. Obviously, prevention is the best treatment. Patients who cannot turn themselves require frequent repositioning. Alternatively, patients at risk can be placed on a fluidized air bed, which distributes pressure evenly throughout the body.

Once a pressure sore forms, treatment is directed at caring for the wound and placing the patient on a fluidized air bed to prevent further pressure-related damage. After the wound is debrided and is sufficiently clean, reconstruction is considered. The best candidates for reconstruction are those who are alert and cooperative enough to prevent the recurrence of pressure sores. Patients who are likely to have pressure sores immediately after treatment should be managed with wound care alone. Likewise, patients who have malnutrition or other major systemic illnesses should have these problems addressed before they are considered for reconstruction. Operative treatment is directed at total excision of the ulcer, removal of the underlying bony prominence, and coverage with healthy tissue. Although many sores can be covered with local skin flaps, muscle flaps are of great benefit and are most often used (Figure 24-47).





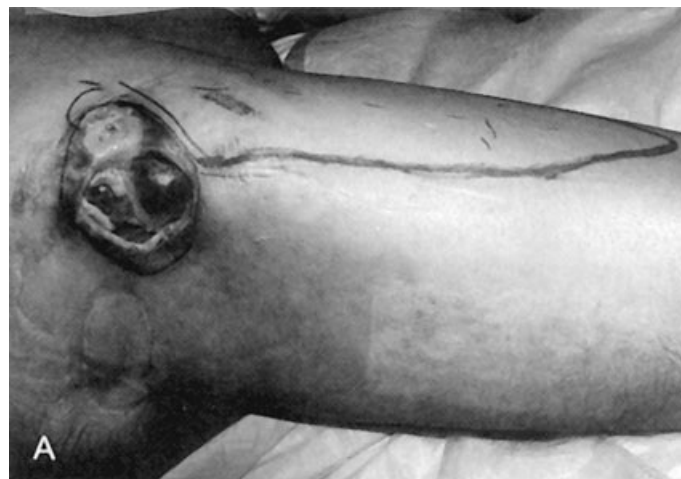

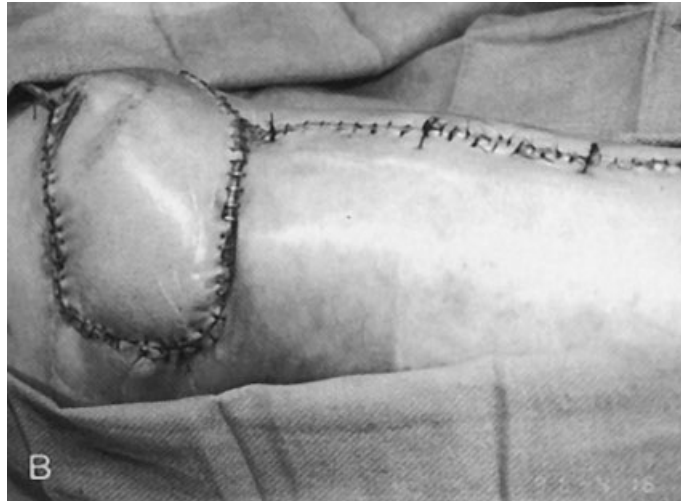

Figure 24-47 **A**, A paraplegic patient with a trochanteric pressure sore. **B**, The sore is closed with a tensor fasciae latae myocutaneous flap. (From Lawrence PF. *Essentials of Surgical Specialties*. 3rd ed. Philadelphia, PA: Lippincott Williams & Wilkins; 2007.)

In patients with spinal cord injuries, virtually any muscle or myocutaneous flap may be used for soft tissue coverage. Commonly used muscles include the gluteus maximus, gracilis, tensor fasciae latae, and hamstrings. However, in ambulatory patients, many of these muscles are needed for ambulation and their function cannot be sacrificed. In addition, because pressure sores may be a chronic problem, when possible, flaps should be designed to allow their reuse if another pressure sore develops.

Abdominal Wall Reconstruction

Goals of abdominal wall reconstruction should be stable and secure protection of the abdominal viscera and prevention of recurrent herniation. When planning reconstruction, the size, location, and nature of the defects and other conditions such as fistulas, adhesion, intra-abdominal sepsis, or hemorrhage should be considered. Reconstruction after tumor resection or uncomplicated hernia repair can be performed immediately. However, delayed reconstruction is warranted with patient instability or any active intra-abdominal issue such as infection.

Partial abdominal wall defects, in which there is loss of skin and subcutaneous tissue with an intact myofascia, can be corrected with skin grafts or local tissue mobilization and advancement. For fascial defects, prosthetic mesh (e.g., polypropylene, expanded polytetrafluoroethylene), fascia lata, or ADM (e.g., Alloderm, Strattice, FlexHD, SurgiMend) can be used to securely cover the defects. ADM mesh has become a popular option because it is readily available, covers large defects, and can be placed in contaminated wounds. Mesh can be placed in different layers of the abdominal wall. The onlay technique places the mesh between the subcutaneous tissue and the anterior rectus sheath. The inlay technique places the mesh between the fascial edges of the rectus muscles. These two techniques have been reported with higher recurrence rates. On the contrary, the underlay technique, in which the mesh is placed below the fascial layers, has been reported with lower recurrence rates.

When direct closure of midline abdominal defect with minimal tension is not feasible, component separation with or without mesh can be performed. Ramirez first popularized component separation in the

1990s. In this method, the external oblique aponeurosis is incised vertically, lateral to the linea semilunaris. The plane between the internal and external oblique muscles is dissected, leading to the separation of the two muscles. This also allows medialization of the rectus abdominis muscle and up to 10 cm of medial advancement of each flap becomes possible.

Perineal Reconstruction

Deformities of the perineal regions often result from malignancy and its resection. Resection often involves vulva, vagina, penis, anus, rectum, and surrounding soft tissues. The majority of these cancer patients are also treated with adjuvant radiation therapy which makes reconstruction even more challenging. However, multiple pedicled flaps from the region can be utilized for effective reconstruction. Commonly used flaps are the vertical rectus abdominis myocutaneous flap, the gracilis muscle flap, the pudendal flap (or Singapore flap), and the thigh flap. Perineal reconstruction faces unique postoperative issues. First, infection and wound breakdown are common because of the high bacterial count in the area. The reconstructed areas are also subject to significant pressure in both recumbent and sitting positions, which may lead to pressure ischemia and subsequent flap necrosis.

Head and Neck Reconstruction

Malignancy involving the head and neck, often intraoral squamous cell carcinoma, is by far the most common disease for which tissue reconstruction in that area may be needed. Trauma and other diseases also produce defects that require reconstruction of the skin of the head and neck, of the intraoral mucosal lining, or of the bone (usually the mandible). In cancer resection, reconstruction is usually performed at the time of tumor ablation. A number of axial-pattern skin flaps and myocutaneous flaps are useful in reconstructing some defects. The most common is the pectoralis major myocutaneous flap (Figure 24-48). Because it is based on the thoracoacromial vessels, the flap can be elevated and tunneled through the neck for use in many areas of the head. Other myocutaneous flaps are also used (e.g., latissimus dorsi, trapezius). Free flaps can also provide excellent reconstruction. Osteocutaneous free flaps, or free flaps that include bone (e.g., radial forearm flap with a portion of the underlying radius, iliac flap with a portion of the underlying iliac crest), may be used when mandibular reconstruction is desired.





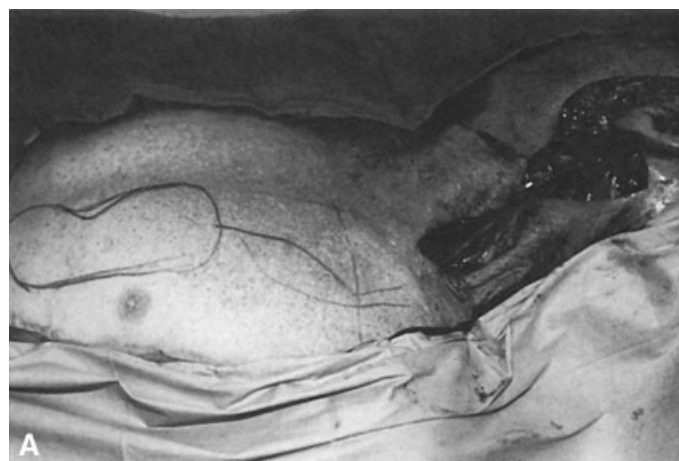

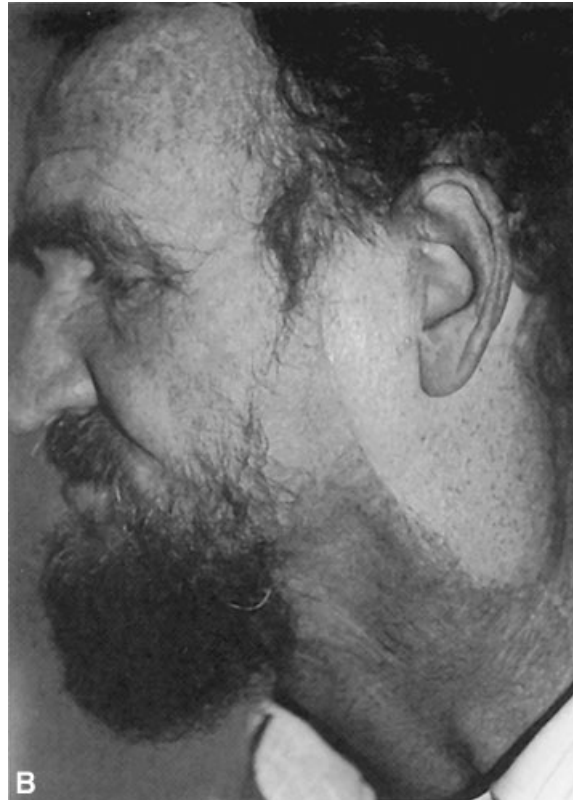

Figure 24-48 A, Radical resection for recurrent squamous cell carcinoma of the cheek and underlying parotid gland. B, After reconstruction with a pectoralis major myocutaneous flap. (From Lawrence PF. *Essentials of Surgical Specialties*. 3rd ed. Philadelphia, PA: Lippincott Williams & Wilkins; 2007.)

AESTHETIC SURGERY

Aesthetic surgery involves improving the form of a normal structure. All aesthetic surgery is considered elective and should be undertaken only under optimal conditions and with the patient's clear understanding of all aspects of the surgery and recovery. Because these operations are directed at correcting perceived abnormalities, extensive preoperative consultation is required to understand such perceptions and how surgery will affect them. Aesthetic surgery is broadly divided into body-contouring surgery and surgery of the aging face. Some operations are performed for either aesthetic or reconstructive purposes (e.g., **rhinoplasty** can be performed to improve the nasal profile or to correct a nasal deformity caused by trauma).

Body-Contouring Surgery

Surgery of the Breast

Surgery of the breast involves changing both the shape and the size of the breast. It includes **reduction mammoplasty**, **augmentation mammoplasty**, and **mastopexy**.

Operations aimed primarily at reducing the size of the breast (reduction mammoplasty) are reconstructive. Excessively large breasts create both physical and psychological problems. Physical problems include neck and back pain, posture-related problems, grooves in the shoulders created by bra straps, numbness of the arms, and skin problems within the inframammary fold. Psychological problems occur in adolescents who are teased by their peers for having ample breasts at a young age. The goal of reduction mammoplasty is to reduce the size

of the breast, elevate the nipple position, and preserve the blood supply to the nipple–areola complex (Figure 24-49). Most of these operations leave the nipple–areola complex attached to a pedicle of underlying breast tissue from which it receives its blood supply. These procedures are described by the orientation of the pedicle (e.g., inferior pedicle, superior pedicle, central pedicle). The correct nipple location must be chosen immediately preoperatively with the patient upright. At this time, all skin markings for the reduction are made.

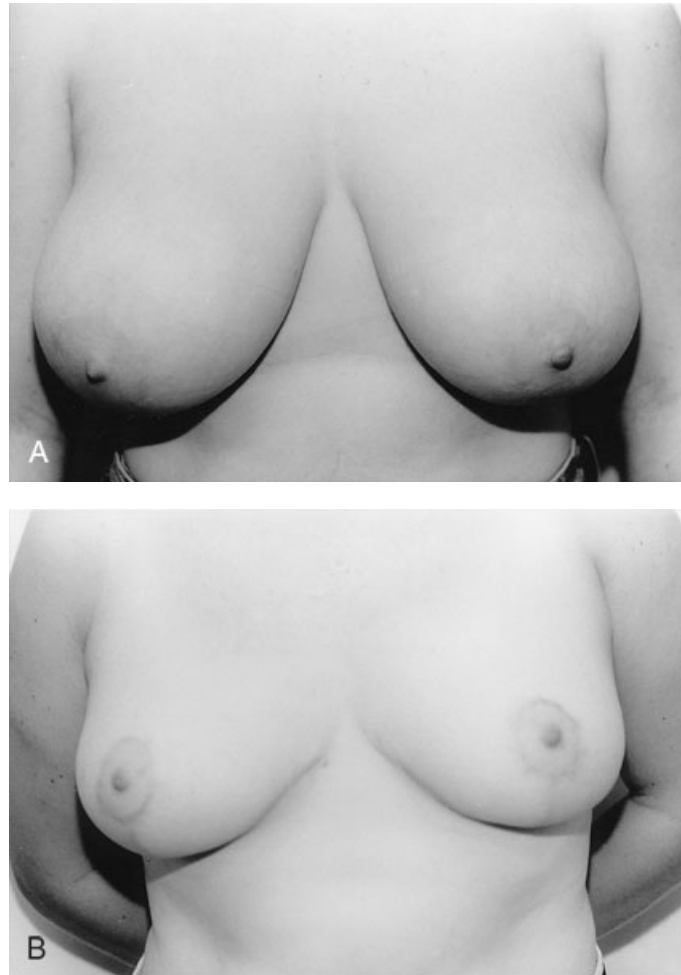

Figure 24-49 A, Mammary hyperplasia. B, After bilateral reduction mammoplasty. (From Lawrence PF. *Essentials of Surgical Specialties*. 3rd ed. Philadelphia, PA: Lippincott Williams & Wilkins; 2007.)

Breasts that are considered too small can be enlarged through breast augmentation (augmentation mammoplasty). Breast implants are placed either directly beneath the breast tissue (subglandular) or beneath the pectoralis major (subpectoral or submuscular) by various approaches in skin incisions. Implants that are currently in use are constructed of an outer silicone shell filled with either silicone or saline. A round-shape implant is most commonly used in the United States. The most recent generation of silicone implant is made of cohesive silicone gel and is form-stable, which offers a more natural breast shape. Implant leak or rupture is rare but is best evaluated by magnetic resonance imaging (MRI). The current FDA guideline recommends for MRI screening for silent rupture 3 years after augmentation with silicone implants and every 2 years after that. The most common problem with implants is breast firmness, which can result from excessive scar tissue or

from a capsule that normally forms around all implants. Capsular contractures cause symptoms in 15% to 20% of patients, and a few may require reoperation.

When breast size is adequate but shape is inadequate because of ptosis or sagging caused by pregnancy, aging, or weight loss, then a mastopexy, or breast lift, may be done. The nipple position is elevated by an appropriate skin excision. In some patients, breast augmentation is combined with mastopexy.

Breast implant–associated anaplastic large cell lymphoma (BIA-ALCL) is a rare type of a CD30-positive peripheral T-cell lymphoma that develops around breast implants. The most common symptom of BIA-ALCL is a late-onset seroma. Therefore, patients who present with periprosthetic seromas at least 1 year after implantation should be screened for BIA-ALCL using CD30 immunohistochemistry and flow cytometry. The pathophysiology of this disease is largely unknown. However, recent studies have found that the incidence of BIA-ALCL is higher in patients with textured implants as opposed to those with smooth implants. BIA-ALCL follows an indolent course, and its prognosis is excellent, especially in patients who are diagnosed in the early stages of the disease.

Abdominoplasty

Reshaping the abdominal wall usually involves the excision of abdominal skin and fat (abdominoplasty) and the repair or tightening of the rectus abdominis muscle (repair of rectus diastasis). The latter is considered reconstructive in women because it addresses abnormalities of the abdominal wall that result from pregnancy and childbearing and the resultant symptoms of back pain and inadequate abdominal support. Although a low abdominal incision is most commonly used, a vertical orientation or another orientation may be required if previous surgical scars are present. In general, the goal of skin excision is to remove the skin between the umbilicus and the pubic hair region. The abdominal skin and fat are elevated from the underlying musculature (from the pubic region up to the costal margin), the abdominal wall muscles are invaginated, the laxity is removed by sutures, and the excess skin is removed. The umbilicus is left attached to the underlying abdominal wall and is repositioned after skin excision (Figure 24-50).

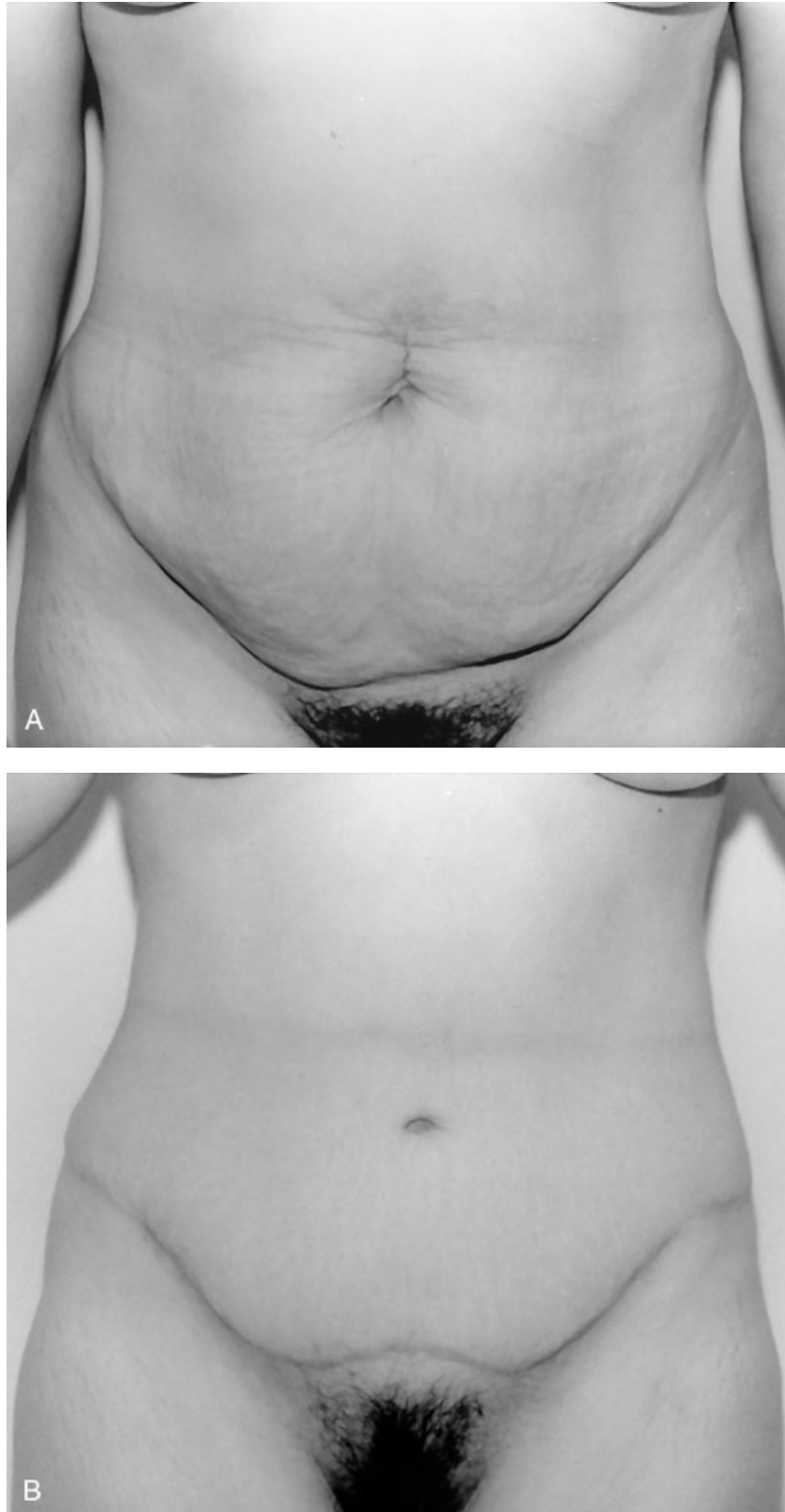

Figure 24-50 A, After her childbearing years, this patient underwent abdominoplasty. B, Six months after surgery. (From Lawrence PF. *Essentials of Surgical Specialties*. 3rd ed. Philadelphia, PA: Lippincott Williams & Wilkins; 2007.)

Suction-Assisted Lipectomy

Suction-assisted lipectomy is directed at the removal of fat collections that are out of proportion to the patient's normal subcutaneous fat distribution. These procedures are not for obese patients, nor are they designed for weight reduction. Rather, they are performed on patients who are close to their ideal weight. In women, the lateral hips, thighs (saddlebags), legs, and abdomen are most commonly treated. In men, the hip rolls (love handles) and abdomen are often suctioned.

Through small incisions, suction cannulae are introduced. When connected to two atmospheres of suction, the normally solid fat can be aspirated as a semisolid material. Ultrasound assistance can be utilized for cavitation of the adipose tissue to aid in suction lipectomy. Important technical considerations include appropriate fat removal, preservation of a normal subcutaneous fat layer, and prolonged postoperative compression (6 to 8 weeks).

Surgery of the Aging Face

The effects of aging are often seen in the skin and underlying tissue of the face, including the eyelids, forehead, and neck. These changes are produced by a combination of factors, including gravity, atrophy or thinning of the skin, and sun damage. Although these processes are most evident in the skin, the underlying fat and musculature of the skin and neck are also affected. The signs of aging are predominantly sagging (ptotic) skin, wrinkles, and herniation of the underlying fat. The age at which these changes appear is variable. Some individuals in their 30s benefit from surgical correction of the aging process, particularly if they have a hereditary predisposition to early signs of aging or if they have had excessive sun damage. Most patients seek such surgery in the fifth, sixth, or seventh decade of life.

Facelift

A facelift, or **cervicofacial rhytidectomy**, is directed at correcting the effects of aging, generally below the level of the eyes and including the neck. Areas that are most affected include the nasolabial folds, jaw line (jowls), and neck. In this procedure, the skin of the face and neck is lifted from the underlying skin and facial musculature to a variable degree through an incision placed in front of, beneath, and behind the ear, and within the hairline. A small submental incision is also used. Usually, a deeper layer of facial muscle and platysma is also dissected. During the operation, this deeper layer (the superficial musculoaponeurotic system) is tightened, excess fat from the neck is removed, and the excessive skin is resected (Figure 24-51). The most feared complication is injury to the branches of the facial nerve that run beneath the superficial musculoaponeurotic system. Other complications include bleeding and skin slough, seen mostly in cigarette smokers.



Figure 24-51 A, Before upper- and lower-lid blepharoplasty. B, After surgery. (From Lawrence PF. *Essentials of Surgical Specialties*. 3rd ed. Philadelphia, PA: Lippincott Williams & Wilkins; 2007.)

Blepharoplasty

Recontouring of the eyelids is achieved with **blepharoplasty** because these structures are changed very little by a facelift (Figure 24-51). This procedure removes excess skin from both the upper and lower eyelids. Fat pockets within the eyelids tend to become much more pronounced with age. Fat pockets in the lower eyelids give the impression of “bags” beneath the eyes. Some patients have a strong family predisposition to lower-lid fat pockets and benefit from a lower-lid blepharoplasty at a young age.

For an upper-lid blepharoplasty, the incision is placed within the normal eyelid crease above the eye. In the lower eyelids, the incision is placed just beneath the eyelashes. Through these incisions, fat from the pockets is appropriately resected, and excess skin and muscle (orbicularis oculi) are removed. Newer concepts allow fat repositioning to obtain a more youthful appearance. Major complications result from bleeding or excess skin removal.

Laser-Assisted Skin Resurfacing

The carbon dioxide laser has been an important tool for the removal of fine lines and wrinkles from the face, with or without incisions to remove excess skin. The target of this laser is water within the skin. As the laser is applied to an area of skin, the superficial layers are vaporized because the water molecules absorb the energy from the laser beam. As these areas heal, the skin appears more taut and has fewer wrinkles. The development of a computerized pattern generator slaved to a CO₂ laser that allows a grid of laser points to be set down in a single burst allows the use of this technology for resurfacing of the entire face, segmental resurfacing of specific areas of the face, and blepharoplasty. Other ablative (surface-removing) and nonablative (surface-retaining) techniques can be used to tighten skin and treat other skin lesions. Nonablative laser techniques do not induce epidermal vaporization; therefore, recovery is faster and easier. Lasers are also used for tattoo and vascular lesion removal.

Rhinoplasty

Patients seek changes in the shape of the nose because of trauma or a desire to improve the normal nasal profile. In cases of trauma, the operation is considered reconstructive (Figure 24-52). In other cases, the correction is considered aesthetic. In both cases, the rhinoplasty is performed in much the same way. Although this complex operation is being performed, attention must be given to the nasal airway. When this airway is obstructed, surgery on the nasal septum, nasal valve, or turbinates may be needed.



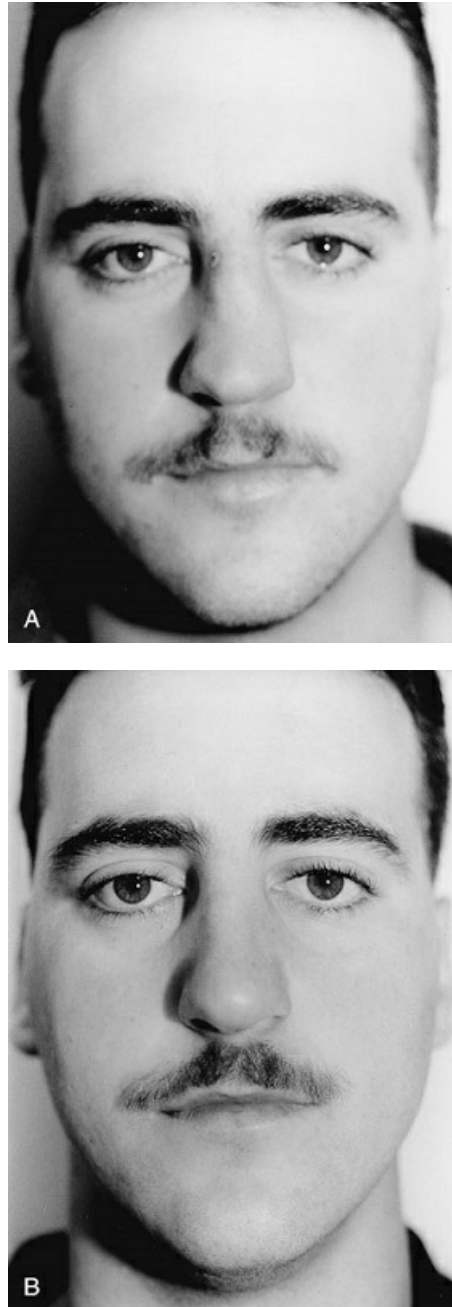

Figure 24-52 A, A young man with a posttraumatic nasal deformity. B, After reconstructive rhinoplasty. (From Lawrence PF. *Essentials of Surgical Specialties*. 3rd ed. Philadelphia, PA: Lippincott Williams & Wilkins; 2007.)

Through incisions that are usually placed within the nose, the nasal cartilage and bones are exposed. They are reshaped to give a better profile. Common areas of patient concern are a broad nasal bridge, a dorsal hump, or a bulbous nasal tip. Because the nasal bones are usually cut, postoperative support is required with a splint and nasal packs.

Chemical Peels

Chemical peels induce regeneration of skin by the controlled creation of a partial-thickness injury. Superficial peels penetrate to the epidermal–dermal junction and help correct mild dyschromia, melasma, and keratosis.

Jessner's solution (a mix of resorcinol, salicylic acid, and lactic acid in 95% ethanol), salicylic acid, and alpha hydroxy acid are commonly used. Twenty percent to 30% trichloroacetic acid (TCA) peels are commonly utilized for medium-depth peels. TCA penetrates the papillary and upper reticular dermis and thus corrects superficial rhytids. Phenol (carbolic acid)–croton oil peels penetrate into the upper to mid-reticular dermis and treat both fine and coarse rhytids and irregular pigmentation. Both hypo- and hyperpigmentation can occur as side effects from chemical peels.

Botulinum Toxin

Botulinum toxin injection is the most commonly performed cosmetic procedure in the United States. Botulinum toxin A is an exotoxin derived from the bacterium *Clostridium botulinum*. This toxin targets the SNAP/SNARE docking protein in the presynaptic nerve and inhibits the release of acetylcholine. Consequently, this weakens the action of postsynaptic musculature and thus smoothes wrinkles. Its effect lasts for 3 to 6 months with minimal complications. Botox (Allergan, Irvine, CA) was the first agent approved by the FDA for forehead lines, crow's feet lines, and glabellar lines. Dypor® (Medicis Aesthetics, Scottsdale, AZ) and Xeomin (Merz Pharmaceuticals, Greensboro, NC) are also approved by the FDA for glabellar rhytids. Their uses, however, expanded beyond FDA-approved purposes. Botulinum toxin injection is contraindicated for patients with neuromuscular disorders such as myasthenia gravis or Lambert-Eaton syndrome.

Soft Tissue Fillers

Injectable fillers are a popular method for soft tissue volume restoration. Both biologic and synthetic fillers and autologous fat are widely used. In fact, injection of soft tissue filler is currently ranked as the second most frequently performed rejuvenation procedure following botulinum toxin injection. Autologous fat injection is commonly used to restore subcutaneous volume in the various parts of the body, including areas of depressed scars, radiation damage, chronic ulcers, congenital deformity such as pectus excavatum, and other soft tissue defects. In autologous fat injection, immunogenicity, allergic response, and toxicity are not concerns. Achieving satisfying results, however, depends on several variables such as harvest methods, the types of fat, and the skills of injectors. The longevity of results can also be unpredictable. Synthetic biodegradable materials, such as hyaluronic acid, calcium hydroxyapatite, and poly-L-lactic acid, are widely used as filler agents. Hyaluronic acid fillers (e.g., Juverderm Voluma, Restylane, Belotero Balance) have become the most popular filler materials because of ease of use, natural results, and relatively low complication rates. Hyaluronic acid is a type of GAG that naturally exists in human tissue and therefore has no immunogenicity. It will create volume for 4 to 12 months before eventually degrading.

Calcium hydroxyapatite is synthetically created with calcium and phosphate ions and is identical to the mineral portion of the bone. This was initially used for oral-maxillary defects and vocal cord insufficiency. Radiesse (Merz Aesthetics, Raleigh, NC) is made of calcium hydroxyapatite microspheres suspended in an aqueous carrier gel. The FDA approved its use for the correction of moderate-to-severe facial folds and rhytids and for the correction of HIV-associated lipoatrophy in 2006. The volume typically lasts from 9 to 18 months as the microspheres are slowly degraded into calcium and phosphate ions and cleared from the body. Poly-L-lactic acid (Sculptra, Galderma, SA) is a synthetic, biodegradable polymer derived from the α -hydroxy acid family. It is currently approved by the FDA for mid-to-deep facial rhytids and folds and for volume augmentation for HIV lipoatrophy. Microparticles of poly-L-lactic acid are degraded by hydrolysis and

replaced by collagen. The effect typically lasts for 2 years.

SUGGESTED READINGS

- Althubaiti G, Butler CE. Abdominal wall and chest wall reconstruction. *Plast Reconstr Surg*. 2014;133(5):688–701.
- Carruthers J, Carruthers A, Humphrey S. Introduction to fillers. *Plast Reconstr Surg*. 2015;136(5 suppl):120S–131S.
- Curtis W, Horswell BB. Panfacial fractures: an approach to management. *Oral Maxillofac Surg Clin North Am*. 2013;25(4):649–660.
- Silverstein MJ, Mai T, Savalia N, et al. Oncoplastic breast conservation surgery: the new paradigm. *J Surg Oncol*. 2014;110(1):82–89.
- Sosin M, Devulapalli C, Fehring C, et al. Breast cancer following augmentation mammoplasty: a case-control study. *Plast Reconstr Surg*. 2018;141(4):833–840.

Sample Questions

Questions

Choose the best answer for each question.

1. The skin is the largest organ of the body and serves as the primary defense against the environment. The skin serves important functions in both homeostasis and thermoregulation. Several distinct layers make up the human skin. Which of the following statements best describes the structure of the human skin?
 - A. Skin is divided into two embryologically distinct layers: the epidermis and the subcutaneous fatty layer.
 - B. The pigment-containing melanocytes are located in the epidermis.
 - C. The dermis contains the pilosebaceous apparatus and the eccrine and apocrine units.
 - D. The dermis is two times thicker than the epidermis.
 - E. The epidermis contains a rich vascular network and epidermal projections known as rete pegs that extend down into the underlying dermis.
2. A patient presents to the emergency department 10 days after an open appendectomy. The patient has mild pain, redness, and irritation at the operative site. The chief resident performs an incision and drainage of the wound. The abdominal wall fascia is noted to be completely intact. The wound is gently cleansed and sterile dressing applied. The attending surgeon and chief resident decide not to reclose the wound. Which statement regarding this type of wound healing is most accurate?
 - A. Epithelialization from the wound margins proceeds at approximately 1 cm/day in a concentric pattern.
 - B. Wound healing by secondary intention is characterized by a prolonged inflammatory phase that

- persists until the wound is covered with epithelium.
- C. Wound contraction rarely occurs in wounds that heal by secondary intention.
 - D. Delayed primary closure or healing by tertiary intention involves resection of the previously healed scar.
 - E. Open contaminated wounds are more likely to develop infections and therefore should be closed whenever possible.
3. A 79-year-old woman has a large squamous cell carcinoma of the right lower extremity. She will require a wide skin resection that will be approximately 6×6 cm in diameter. You are quite certain you will not be able to close this defect primarily. At your preoperative visit, you have informed the patient that you feel that a skin graft would be best to close the defect. Which of the following is the most appropriate statement about a skin graft?
- A. A split-thickness skin graft has greater primary contraction and less secondary contraction.
 - B. A full-thickness skin graft has greater primary contraction and more secondary contraction because of the full complement of dermal appendages.
 - C. Unlike a xenograft, an allograft is harvested from the same person it will be used on to repair the wound.
 - D. An allograft (homograft) is typically harvested from one individual and transplanted to another individual of the same species.
 - E. A split-thickness skin graft is typically harvested with a special instrument and contains only epidermis that may be “meshed” for greater surface area coverage.
4. A 56-year-old female comes into your office for evaluation of a raised brown lesion on the right cheek. The lesion has been present for several years; however, she feels that the lesion is starting to increase in size. Which of the following is the most accurate statement about such a skin lesion?
- A. Dysplastic nevi have the potential for malignant transformation and may have irregular borders and varying shades of pigmentation.
 - B. All nevi should be excised to rule out malignant transformation regardless of size, shape, or color.
 - C. Actinic keratoses are usually “stuck on” in appearance, elevated, brown, and greasy feeling.
 - D. Hemangioma is the most common benign tumor of infancy and consists of an abnormal collection of blood vessels that rarely resolves on its own.
 - E. When excising a skin lesion, the incision should be oriented, so that the long axis of the incision runs perpendicular to the lines of relaxed skin tension.
5. A 31-year-old male presents to your office stating that the side of his nail has been painful for several days. There is no drainage, and he denies fever or chills. Which of the following statements is most accurate?
- A. This condition may be diagnosed by observing Kanavel’s four signs.
 - B. Lacerations of the hand from human bites should be closed tightly and often do not require antibiotics.

- C. A paronychia is an infection of the lateral nail fold and usually presents as a small collection of purulent material at the side of the nail.
- D. A felon is a purulent infection of the thenar eminence that is usually painful and may be drained by various methods.
- E. Hand infections are usually self-limited and rarely need result in functional deficits of the extremity.

Answers and Explanations

1. Answer: C

The skin is the largest organ of the body. The epidermis is devoid of vasculature. The dermis is 15 to 40 times thicker than the epidermis. The dermis contains the pilosebaceous apparatus, eccrine and apocrine units, nerves, and organs such as pacinian and Meissner's corpuscles. For more information on this topic, please see the section on Skin Structure.

2. Answer: B

Healing by primary intention involves the suture closure of a clean wound. Healing by secondary intention is marked by a prolonged inflammatory phase; these wounds will heal as long as there is no marked infection or foreign body. Wound contraction greatly reduces the size of these wounds, and healing by secondary intention is indicated for severely contaminated or infected wounds. For more information on this topic, please see the section on Wound Healing.

3. Answer: D

Split-thickness skin grafts include the epidermis and a portion of the dermis. Full-thickness skin grafts typically have greater primary contraction because of their higher elastin fiber content but less secondary contracture, whereas split-thickness skin grafts undergo less primary contracture and greater secondary contracture. An allograft is harvested from one individual (usually a cadaver) and transplanted to another individual; it will eventually be rejected. For more information on this topic, please see the section on Skin Grafts.

4. Answer: A

The nevus is the most common lesion in the adult. Not all nevi need to be excised. Lesions should be excised if they have had a recent change in shape, elevation, or color. Seborrheic keratoses are benign, raised, waxy, "stuck-on" lesions. Actinic keratosis is typically rough and irregularly shaped and may be brown. Ninety percent of all hemangiomas involute by age 9. Skin excisions should run parallel to the lines of relaxed skin tension. For more information on this topic, please see the section on Types of Lesions under the heading Management of Benign Skin Lesions.

5. Answer: C

Tenosynovitis is a painful inflammation of the tendon sheath. Diagnosis is made by observing Kanaval's four signs: the finger held in slight flexion, fusiform swelling, tenderness of the tendon sheath, and pain on passive extension. Human bites should never be closed. Patients are typically admitted and treated

with IV antibiotics. A felon is a purulent infection of pad of the finger. Hand infections can be devastating if not treated promptly and can result in restricted motion. For more information on this topic, please see the section on Hand Surgery.

Cardiothoracic Surgery: Diseases of the Heart, Great Vessels, and Thoracic Cavity

Irina Shakhnovich, Gary Randall Green, Peyman Benharash, and Kwame S. Amankwah

Cardiovascular diseases are the most common causes of significant morbidity and mortality in all sectors of the population. Enormous resources are consumed in treating these diseases, and it remains a major concern to patients, physicians, and policy makers alike. This chapter discusses cardiovascular system pathology, including ischemic heart disease, valvular diseases, acquired traumatic lesions, and aneurysmal degenerations.

DISEASES OF THE HEART

ANATOMY

The heart is a hollow, muscular organ that provides the physical force necessary to deliver oxygen-rich blood to the body and to return oxygen-poor blood to the lungs. The anatomy of the normal heart is well suited for this task, because blood destined for the lungs is kept separate from blood destined for the periphery. The atria receive blood from the peripheral or central circulation and send it through one-way atrioventricular valves (tricuspid on the right; mitral on the left) into the primary pumping chambers, or ventricles. The left ventricle, which delivers blood against systemic vascular resistance, is more muscular than the right ventricle, which delivers blood against the less-resistant pulmonary circuit. The heart is an end organ that receives its circulation from the epicardial coronary arteries that arise from the left and right sinuses of Valsalva, distal to the aortic valve. The left main coronary artery branches into the left anterior descending (LAD) coronary artery and the circumflex coronary artery. Each of these in turn may give off additional branches. The right coronary artery usually supplies the posterior descending coronary artery distally and a posterolateral branch (Figure 25-1). The blood supply to the sinus and atrioventricular nodes usually arises from the right coronary artery and often explains the occurrence of heart block in the presence of a right coronary occlusion or infarct.

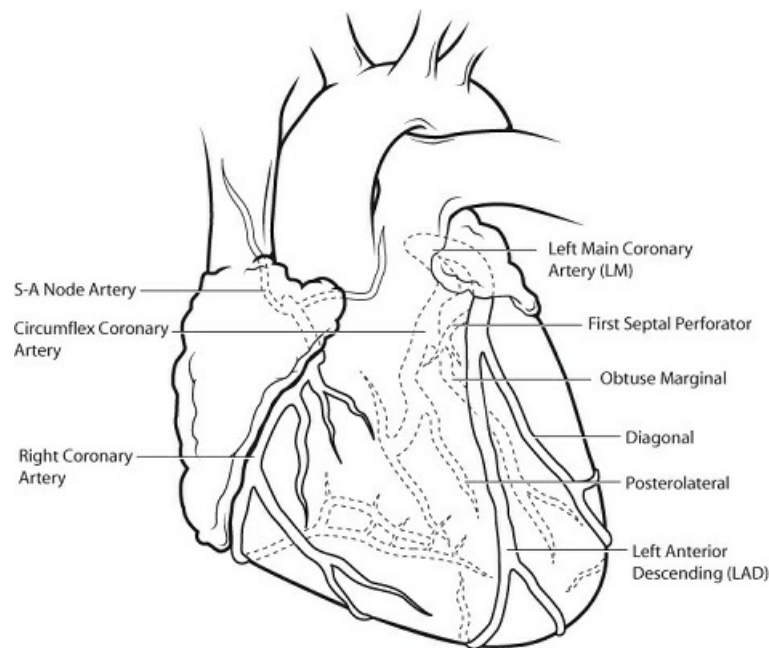

Figure 25-1 Diagram of heart and coronary arteries. S-A node, sinoatrial node. (From Lawrence PF. *Essentials of Surgical Specialties*. 3rd ed. Philadelphia, PA: Lippincott Williams & Wilkins; 2007.)

As an end organ, the heart is affected by the same physiologic disturbances that affect peripheral organs. The ability of the heart to provide blood to the periphery may be adversely affected by any alteration in the normal anatomy of the heart (e.g., defects of the atrial or ventricular septum, valvular incompetence or stenosis, and coronary artery obstruction).

PHYSIOLOGY: CARDIAC FUNCTION AND ITS ASSESSMENT

Physiologic manipulation of the circulation is essential for treating patients with cardiovascular disease. It should always be recognized that cardiac function can be clinically assessed with simple parameters (blood pressure, urine output, skin color and texture, mental status, and heart rate). Unfortunately, these measurements do not always reflect changes in cardiac function until deterioration has occurred, sometimes irreversibly. Earlier detection of myocardial dysfunction is possible with both noninvasive and invasive techniques that permit pharmacologic and mechanical intervention to halt deterioration.

A catheter can be placed via a central vein so that its tip lies within the thoracic cavity to monitor **central venous pressure (CVP)**. The limitation of the CVP is that it does not directly measure the function of the left side of the heart. It measures the ability of the right side of the heart to deal with the volume load delivered by systemic veins and can be useful in detecting compromised left ventricular function (in patients who do not otherwise have heart disease). When there is intrinsic cardiac disease, the response of the left side of the heart will likely differ from that of the right side. Further, any clinical derangement that affects both the systemic volume and, indirectly, pulmonary vascular resistance may alter CVP without actually altering cardiac function. A single CVP measurement will probably overassess or underassess the dysfunction. A record of changes in CVP over time is more useful than an isolated measurement.

A flow-directed pulmonary artery catheter may be inserted into a large central vein and “floated” through

the right heart and out into the pulmonary artery (Figures 25-2 and 25-3). This is usually done with a Swan-Ganz catheter, which can be used to measure CVP, pulmonary artery pressure, pulmonary capillary wedge pressure (PCWP), and cardiac output. When the balloon on the end of the catheter is inflated, the catheter can be wedged into a small pulmonary artery. The pressure measured in this position is called the PCWP. By the laws of hydraulics, this will reflect left atrial pressure, which, in the absence of mitral valve disease, reflects pressure in the left ventricle at the end of diastole when the mitral valve is open (left ventricular end-diastolic pressure [LVEDP]). In turn, this pressure reflects the left ventricular end-diastolic volume component of cardiac output. According to Starling's law, left ventricular muscle contractile force is proportional to myocardial fiber stretch: the greater the volume of blood within the ventricle is at the end of diastole, the greater the force of contraction is and therefore of cardiac output. Because rapid and accurate bedside methods to measure end-diastolic volume are not readily available, measurements of LVEDP are used instead. LVEDP is used as a guide to the volume status, or filling pressure, of the heart. The translation of left ventricular end-diastolic volume into a clinically useful pressure measurement (LVEDP) assumes that compliance of the ventricle remains constant. However, that is not always the case. Certain clinical conditions that acutely alter left ventricular compliance (e.g., left ventricular hypertrophy, acute myocardial infarction) can change the relation between left ventricular end-diastolic volume and pressure.

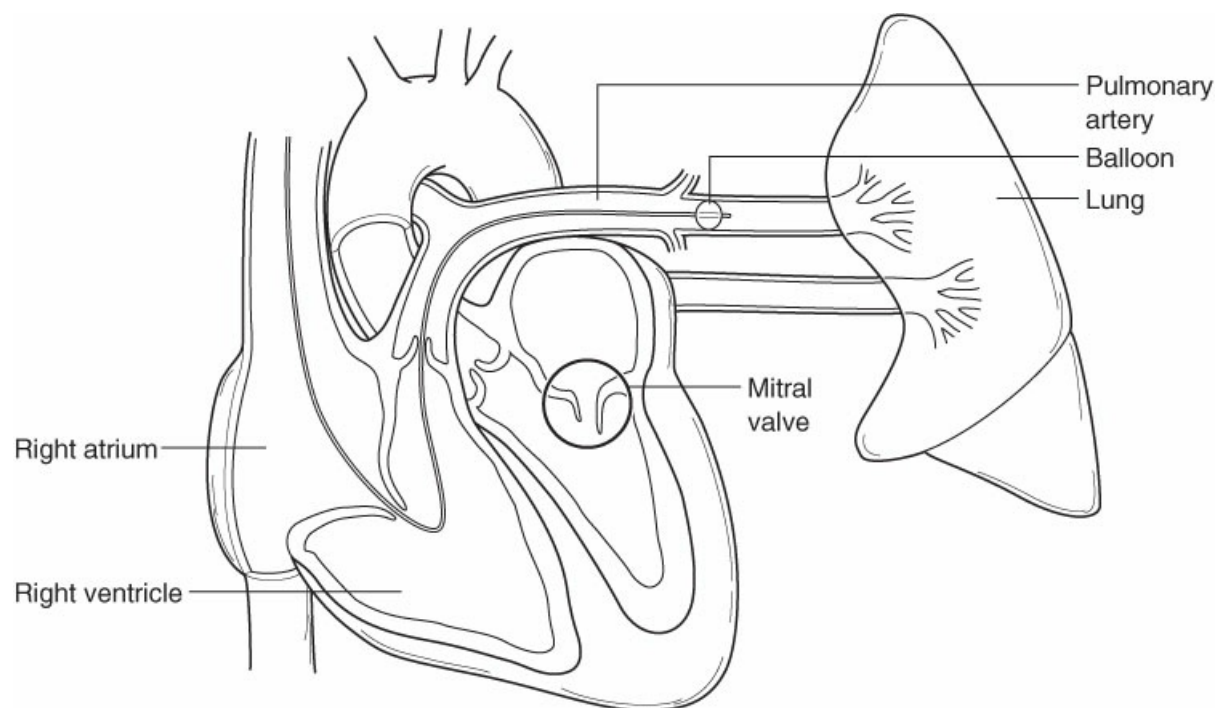

Figure 25-2 A flow-directed pulmonary artery catheter in place. (From Lawrence PF. *Essentials of Surgical Specialties*. 3rd ed. Philadelphia, PA: Lippincott Williams & Wilkins; 2007.)

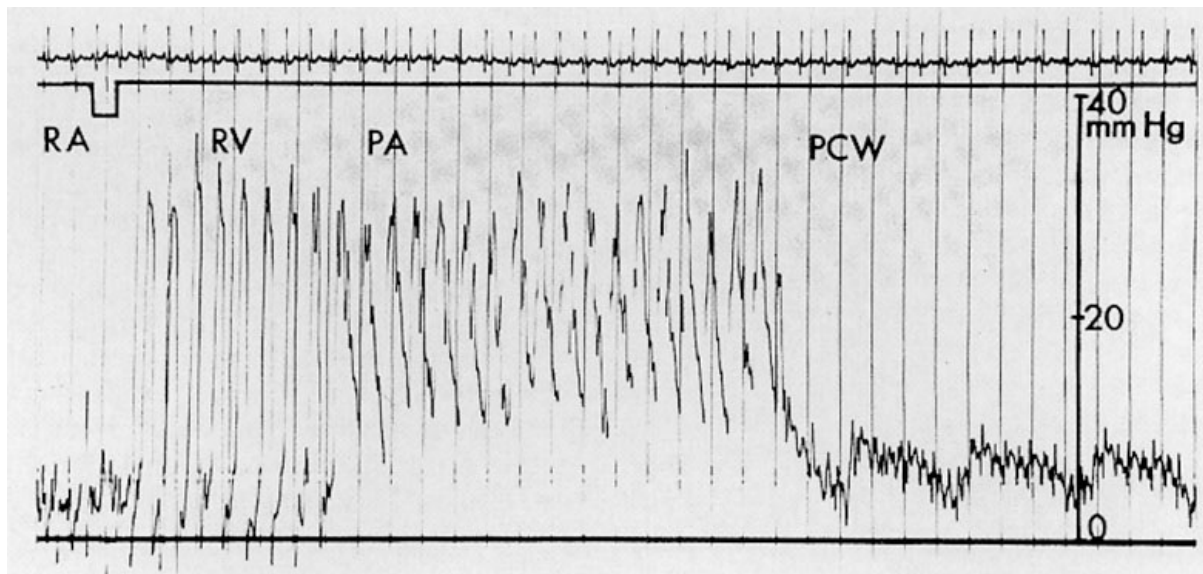

Figure 25-3 Tracing from a flow-directed pulmonary artery catheter. PA, pulmonary artery; PCW, pulmonary capillary wedge; RA, right atrium; RV, right ventricle. (From Lawrence PF. *Essentials of Surgical Specialties*. 3rd ed. Philadelphia, PA: Lippincott Williams & Wilkins; 2007.)

Cardiac output can be measured using the Swan–Ganz catheter by means of thermodilution techniques that use a thermistor at the tip of the catheter. This calculation is combined with blood pressure, CVP, and PCWP to calculate resistance and assess cardiac function. Adding a fiberoptic system that can provide real-time, online measurement of oxygen saturation in the pulmonary artery allows further discrimination in such assessment. The mixed venous oxygen saturation (SvO_2) reflects cardiac index and systemic oxygen delivery as long as hemoglobin levels and oxygen extraction (metabolic activity and work) are accounted for. A decrease in SvO_2 can be caused by a decrease in cardiac output, a decrease in hemoglobin levels, or an increase in the amount of oxygen extracted at the cellular level. Careful assessment is necessary to decide which variable is operational in any given patient. The mixed venous oxygen saturation, although affected by hemoglobin concentration, is a clinically useful tool for moment-to-moment assessment of cardiac function. Table 25-1 shows the basic formulas used to assess myocardial function based on measurements available in an intensive care unit.

TABLE 25-1 Assessment of Myocardial Function

Function	Normal Values
Arterial blood pressure	120/80 mm Hg
Mean arterial pressure (MAP) $\frac{\text{Pulse pressure} + \text{Diastolic blood pressure}}{3}$	70–90 mm Hg
Heart rate	60–100 beats/min
Central venous pressure (CVP)	2–8 mm Hg
Pulmonary artery pressure (PAP)	10–25 mm Hg
Pulmonary wedge pressure (PWP)	6–12 mm Hg

Cardiac index (CI)	2.5–3.0 L/min/m²
Systemic vascular resistance (SVR) $\frac{\text{MAP} - \text{CVP} \times 80}{\text{CO (cardiac output)}}$	900–1200 dyn/sec/cm⁻⁵
Peripheral vascular resistance (PVR) $\frac{\text{PAP}(\text{mean}) - \text{PWP} \times 80}{\text{CO}}$	150–250 dyn/sec/cm⁻⁵
Stroke volume (SV) $\frac{\text{CO}}{\text{Heart rate}}$	60–70 mL/beat
Stroke index (SI) $\frac{\text{SV}}{\text{BSA (body surface area)}}$	35–45 mL/beat/m²
Left ventricular stroke work index (LVSWI) $\text{SI} \times \text{MAP} \times 0.014$	51–61 g/min/m²
Arterial O₂ content (CaO₂) = % saturation (hemoglobin) × 1.39 + 0.003 (PaO₂)	18–20 mol/dL
Arterial O₂ delivery (DO₂) = CI × CaO₂	550–600 mol/min/m²
Mixed venous O₂ saturation (SvO₂)	55%–70%

When these types of invasive monitoring are available, it is easy to distinguish the etiology of hypotension and shock. A patient who is in hypovolemic shock may be diagnosed by clinical signs (trauma, hemorrhage, vomiting, diarrhea, dehydration) and simple bedside measurements (assessment of mucous membranes, skin turgor, urine output, blood pressure, pulse rate). However, when clinical indicators are equivocal, invasive measurements that show low pulmonary artery wedge pressure (PAWP), CVP, and cardiac index usually confirm a low circulating volume. Appropriate therapy is transfusion with blood products or balanced electrolyte solutions. Both clinical and invasive measurements are used to gauge patient response.

Usually, patients who have heart failure because of chronic conditions (e.g., valvular heart disease) or acute problems (e.g., acute myocardial infarction) have elevated PAWP because of inadequate myocardial pump function and diminished cardiac index. However, the caution about the integration of myocardial compliance, wedge pressure, and cardiac index is often forgotten in the setting of acute cardiac dysfunction. For example, a patient who has an acute myocardial infarction, a cardiac index of 1.8 L/min/m², and a wedge pressure of 6 mm Hg is hypovolemic. The patient's edematous infarcted myocardium may require filling pressures greater than the "normal" wedge pressure of 12 to 15 mm Hg to stretch the myocardium sufficiently to generate adequate cardiac output. Conversely, another patient who has an acute myocardial infarction may have a cardiac index of 1.8 L/min/m² but a wedge pressure of 25 mm Hg. This patient is clearly in pulmonary edema and will benefit from a reduction in the filling pressures of the left ventricle to allow improved coronary perfusion of the critical areas of subendocardial myocardial muscle mass. According to Laplace's law, wall tension is directly proportional to the radius of the heart chamber and the pressure within it. Therefore, a dilated left ventricle will have subendocardial perfusion deficits based on transmural pressure gradients within the coronary circulation (especially during diastole, when most coronary perfusion occurs). Reducing the radius of the left ventricle with pulmonary vasodilators (e.g., morphine, nitroglycerin), diuretics (e.g.,

furosemide), or phlebotomy (actual or rotating tourniquets) will decrease wall tension and increase subendocardial perfusion and therefore improve overall cardiac function. In the presence of hypertension, afterload reduction is likewise helpful. Continued low cardiac output may require the use of inotropes, intra-aortic balloon, or emergency invasive intervention.

Vasodilatory shock can be associated with early sepsis or other causes leading to lowering of systemic resistance. In this situation, hypotension may in fact be associated with a high cardiac output and normal or elevated filling pressures. Vasoconstrictive agents are indicated in this situation to maintain adequate pressure to perfuse the end organs.

The shock associated with cardiac tamponade can be very difficult to assess and can lead to a delay in treatment that may be fatal. In this situation, low blood pressure is associated with a low cardiac output, elevated filling pressure, and, usually, elevated systemic resistance. One of the hallmarks of tamponade is “equalization of pressures,” that is, filling pressures on both sides of the heart tend to equalize, systemic pressure drops, pulmonary pressure rises, and pulse pressure may narrow. Treatment requires immediate relief of the tamponade by mechanical interventions such as pericardiocentesis or surgical drainage of the pericardium.

Although invasive monitoring devices provide valuable information, they can cause complications. Depending on the site of insertion, any central venous cannulation can cause hemorrhage and pneumothorax. In a critically ill patient whose condition is acutely deteriorating, proper insertion techniques must be used. The safest approach to introducing a pulmonary artery flotation catheter is a posterior–superior approach to the right internal jugular vein. In this approach, the introducer needle is never in contact with the lung. Lower jugular or subclavian approaches are more likely to cause pneumothorax. They are used especially cautiously in patients with blood dyscrasias and clotting abnormalities, because direct pressure cannot be applied to the subclavian vein or the internal jugular vein beneath the clavicle. In these patients, a high cervical approach to the central veins or the temporary use of the femoral vein is recommended. Perforation of the pulmonary artery with massive **hemoptysis** may occur after insertion of a pulmonary artery catheter. In addition, cardiac arrhythmias can occur when the catheter is passed through the right ventricle. Infectious endocarditis is also a potential problem, especially when the catheter is in place for more than 3 days.

Additional noninvasive means of assessing cardiac function include radionuclide scanning, echocardiography, and cardiac magnetic resonance imaging (MRI). Multiple gated acquisition (MUGA) scans show ejection fractions quite accurately and can therefore categorize cardiac function, but they are not easily performed at the bedside. Echocardiography and transesophageal echocardiography can be performed at the bedside but must be interpreted by an experienced echocardiographer. Cardiac MRI is a newer method of cardiac evaluation and can be very accurate in the assessment of cardiac function but, again, is not available at the bedside. During surgical procedures, a transesophageal echocardiography (TEE) can be used to continuously monitor cardiac volume, function, and wall motion.

CARDIOPULMONARY BYPASS AND MYOCARDIAL PROTECTION

The ability to perform surgery on the heart and great vessels depended on the development of a method to artificially support the circulation and respiration while, at the same time, preventing significant damage to

the heart. This method of support is the heart–lung machine, which consists of multiple components, as shown in Figure 25-4. Either a roller pump or a centrifugal pump substitutes for the pump function of the heart to provide for circulation of blood. Membrane oxygenators exchange blood gases to take the place of pulmonary function. Temperature regulation is maintained by a heater–cooler, and blood lost in the operative field is returned to the machine by suction catheters. Filtering devices, sensors, and traps are present to prevent air and particulate embolization as debris infused into the arterial circulation may lead to stroke and other end-organ damage. Because blood comes into contact with the thrombogenic “foreign” surfaces of the heart–lung machine, systemic anticoagulation with heparin is used to prevent thrombosis. During cardiopulmonary bypass, blood is withdrawn from the venous circulation from the right atrium or the vena cavae. The venous blood collects in a reservoir, is pressurized via the pump, and subsequently passes through an oxygenator, where oxygen levels are replenished and carbon dioxide is removed. The oxygenated blood is then reintroduced into the circulation through either the ascending aorta or a peripheral large artery. Varying degrees of hypothermia are used to decrease the metabolic demand of the body.

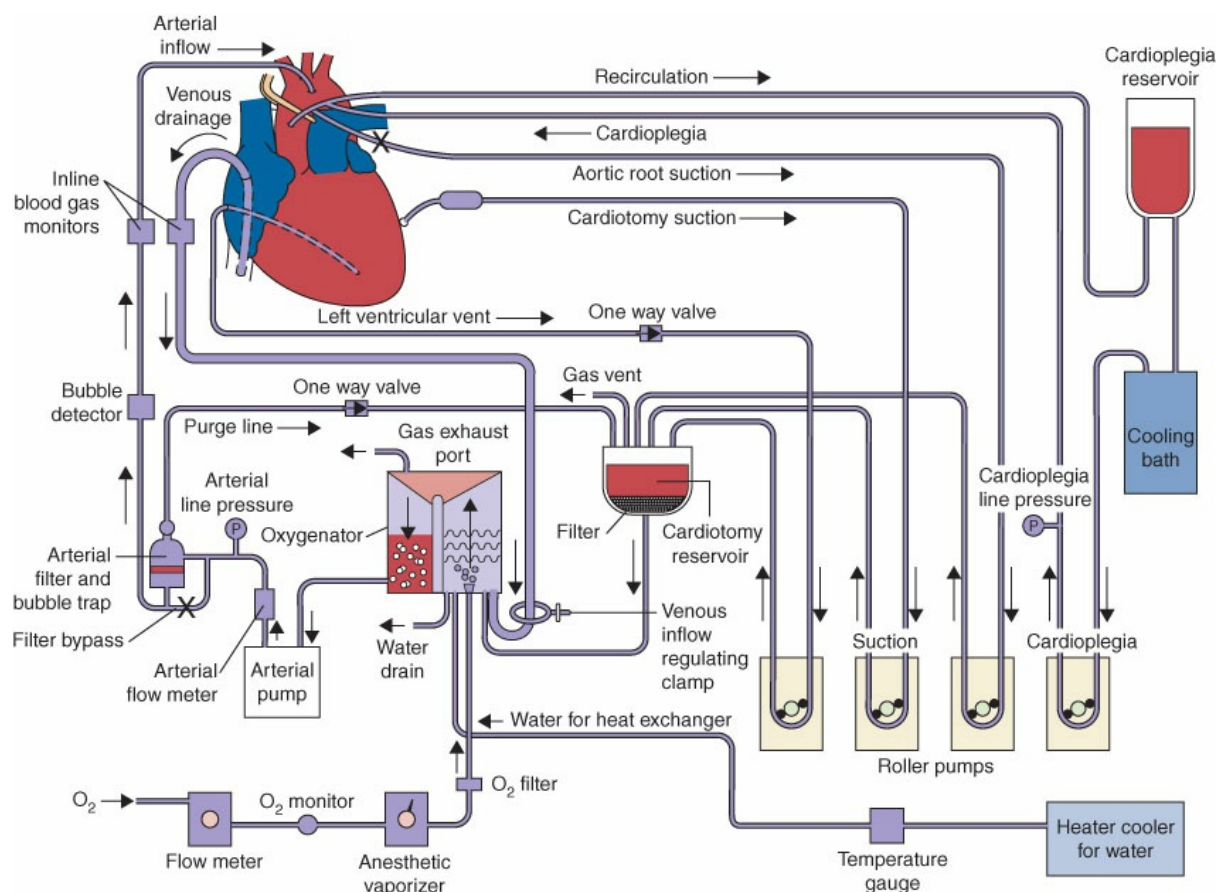

Figure 25-4 Extracorporeal cardiopulmonary bypass circuit. (Reprinted with permission from Morrison WE, McMillan KLN, Shaffner DH. *Rogers' Handbook of Pediatric Intensive Care*. 5th ed. Philadelphia, PA: Wolters Kluwer; 2017; Figure 56-1.)

Most cardiac surgical procedures require temporarily stopping the heart through the use of cardiopulmonary bypass. The goal is to provide a motionless and bloodless field for performing the operative procedure while preventing permanent damage to the heart muscle. The myocardial cells are protected by

minimizing the metabolic demand of the heart while it is deprived of its normal circulation and oxygen supply. Recalling the determinants of oxygen demand (wall tension, heart rate, and contractility), this is achieved by emptying the heart, stopping it, and eliminating any work it must do (taking over its pumping function). This form of myocardial protection requires the use of a solution called cardioplegia, which provides cardiac arrest along with a chemical milieu that preserves myocardial viability. The heart is stopped after initiating cardiopulmonary bypass by applying a cross-clamp to the aorta and delivering cardioplegia into the aortic root and down the coronary arteries. Cardioplegia solutions typically contain high concentrations of potassium (20 to 25 mEq/L) and eliminate the potassium concentration gradient across the cell membrane, inducing electrochemical quiescence of the myocardium. The composition of the cardioplegic solution varies among institutions, but it usually consists of a crystalloid or a blood carrier, a buffer to reverse acidosis that results from anaerobic metabolism, and a hyperosmotic agent (e.g., mannitol) to reduce intracellular edema. To overcome the heterogeneous distribution of antegrade cardioplegia that may result from coronary artery stenosis, some surgeons infuse cardioplegic solution in a retrograde fashion through the coronary sinus. Periods of ischemic cardioplegic arrest lasting 1 to 3 hours are well tolerated. Cardiac activity resumes after normal perfusion is restored with removal of the aortic cross-clamp.

ISCHEMIC HEART DISEASE

Pathophysiology

Ischemic heart disease results from the occlusion or severe stenosis of large epicardial vessels in the heart by diseases such as atherosclerosis of the coronary arterial wall. Other less common etiologies include vasculitis, congenital coronary anomalies, embolic events, and dissection of the thoracic aorta if the ostia of the coronary arteries are involved. In each of these disorders, the underlying pathophysiology is the mismatch of myocardial oxygen supply and demand. Conventionally, a narrowing of more than 50% of the cross-sectional diameter of a coronary artery is considered a flow limiting lesion. The usual manifestation of ischemia is angina pectoris, characterized by substernal chest pain or pressure that may radiate down the arm. Other “anginal equivalents,” however, may be present (e.g., jaw pain, throat pain, arm pain, or dyspnea on exertion). Diabetics and women may not exhibit the typical symptoms of angina and may instead present with vague symptoms such as gastrointestinal (GI) upset, generalized malaise, and dyspnea.

The physiology of oxygen supply to the heart is unique compared with that of other end organs. Although other organs are perfused mainly during systole, the heart receives most (approximately 80%) of its blood flow during diastole, when intracavitary pressure of the heart and the resulting transmural pressure gradient are low. The heart extracts 70% or more of the oxygen carried by capillary blood before the blood is returned to the venous system. Consequently, the heart cannot meet increased metabolic demands by increasing the extraction of oxygen from the blood, as most other organs do. Instead, it must rely on increased blood flow to the myocardium to meet these needs.

The supply of oxygen to the heart is determined by the duration of the diastolic interval (which decreases as heart rate increases or obstruction to left ventricular outflow occurs); the oxygen-carrying capacity of the blood (hemoglobin level and oxygen saturation); and the unimpeded flow of blood through the coronary arteries. Stenosis that narrows the cross-sectional area of a large epicardial coronary artery by more than 75%

(50% cross-sectional diameter) impedes the required increase in blood flow to the bed supplied by that coronary artery when metabolic demand increases.

Demand of the heart for oxygen has three major determinants: (a) wall tension as measured by Laplace's law (tension = $[\text{pressure} \times \text{radius}]/2 \times \text{wall thickness}$); (b) heart rate; and (c) the level of contractility of the heart (Starling's law). Laplace's law summarizes the effects of preload (radius of the chamber and pressure in the chamber during diastole), afterload (pressure during systole), and wall thickness (compensatory changes to chronic increases in afterload).

The etiology of atherosclerotic cardiovascular disease is multifactorial. It is a progressive disease that can appear microscopically, even in adolescents. The lesions develop over time as a complex interaction of lipid deposition within the intima of the vessel wall, along with blood and blood products, fibrous tissue, and calcification. After significant stenosis occurs, symptoms may ensue. In addition, dynamic plaques (intermittent closure), rupture of plaques with hemorrhage into the wall, or acute thrombosis superimposed on these plaques can contribute to episodes of ischemia or to the development of myocardial infarction, even if oxygen demand on the heart is not increased. More recently, factors associated with inflammation and the inflammatory response have been implicated in these changes.

Many factors are recognized as contributing to the development of atherosclerotic cardiovascular disease. These include genetic factors, hypertension, diabetes, obesity, hypercholesterolemia, stress, inactivity, and smoking. Many of these factors can be modified to alter the progressive course of the disease.

Clinical Presentation and Evaluation

History and Physical Examination

Patients may present emergently with acute onset of severe chest pressure or pain (often radiating down the arm), diaphoresis, nausea, and vomiting. Alternatively, patients may acutely develop heart failure manifested by pulmonary edema or hypotension. Such patients are likely to be evolving an acute myocardial infarction or having severe unstable angina. These patients require hospitalization for further emergency diagnosis and treatment.

Other patients have more chronic forms of ischemic heart disease. They often have angina associated with different levels of physical activity. A complete, careful history and physical examination often raises the suspicion of ischemic heart disease. The history should focus on defining the nature and location of the discomfort while identifying factors that bring on the symptoms (e.g., exercise, physical exertion, emotional stress). Angina must be differentiated from other causes of chest pain, such as the epigastric discomfort of heartburn, the chest pain of pericarditis or pleuritis, or the discomfort of bursitis or inflammatory problems in the chest wall. Additional inquiries should be made regarding family history of heart disease, hypertension, diabetes, or connective tissue disorders. Questions should be asked about smoking, exercise, dietary habits, and the use of medications.

The examiner should attempt to elicit signs of coronary artery disease or other diseases that may be associated with atherosclerotic disease of the heart. Peripheral signs of atherosclerosis include carotid bruits, abdominal aortic aneurysms, loss of peripheral pulses, and symptoms of leg ischemia and cerebral ischemia. Signs of heart failure include rales, peripheral edema, and hepatic enlargement. On cardiac examination, the patient may show signs of increased cardiac size and abnormal heart sounds or an irregular rhythm that

suggests heart failure. The presence of any cardiac murmurs should prompt a search for valvular lesions, usually by transthoracic echocardiography.

Diagnostic Evaluation

In the emergency setting, acute changes are often noted on electrocardiogram (ECG), especially when there is ongoing pain. These changes may include Q waves that indicate myocardial cellular necrosis because of the inability of dead cells to become electrically excitable; ST segment elevations caused by the inability of the affected myocyte to repolarize normally; and T wave inversions and QT prolongations that reflect ongoing cardiac ischemia because of delayed repolarization. Creatine phosphokinase isoenzymes and troponin levels are elevated when myocardial cellular damage has occurred.

In the more chronic situation, if the index of suspicion for ischemic heart disease is high, further diagnostic studies are often needed. The usual process is to proceed to stress testing. Stress is induced to increase the metabolic demands of the heart and can be accomplished by physical exercise or by medications causing coronary vasodilatation and steal from territories with significant stenosis. The patient who is physically able exercises progressively to gradually increase heart rate and myocardial O₂ consumption, usually by walking and running on a treadmill at increasing rates and levels of inclination while blood pressure and ECG are monitored. The patient is questioned about any symptoms of angina. The onset of symptoms, especially when associated with significant ECG changes, is considered positive for ischemia. The development of hypotension associated with a stress test is an ominous sign that strongly suggests left main vessel or critical triple-vessel disease. The accuracy of a stress test alone is approximately 70%. The accuracy can be increased to approximately 90% with the addition of thallium or technetium. A stress thallium examination shows electrocardiographic changes of ischemia if they are present and graphically locates the ischemic myocardium by reduced tracer uptake in ischemic areas. In this test, the radioisotope is injected intravenously, and the heart is scanned before and after stress is induced. Ischemic areas show diminished radiolabeled tracer activity (Figure 25-5). Resting echocardiography easily shows regional wall motion abnormalities consistent with ischemia or infarction, and allows estimates of valvular dysfunction, pulmonary artery pressures, and chamber size. In patients with normal resting values, an inotropic challenge with dobutamine may unmask an ischemic myocardium.

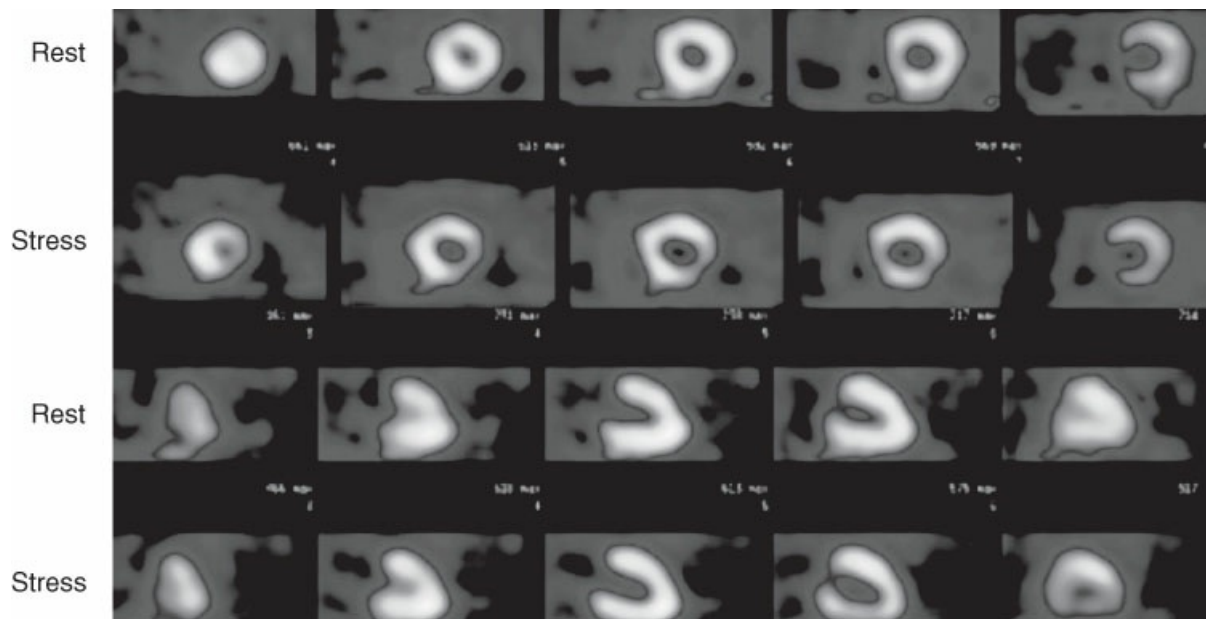

Figure 25-5 Myocardial perfusion imaging. Myocardial perfusion scan from a 61-year-old woman presenting with recurrent typical exertional chest pain (CP). Test was stopped because of typical chest discomfort (CD); electrocardiography shows 1-mm ST depression. Findings: No rest perfusion abnormalities. During stress, moderate severe ischemia in the lateral wall from apex to base (6 of 25 segments, typical left circumflex coronary artery [LCx] territory). Subsequent coronary angiogram: LAD 40% stenosis, LCx totally occluded distally, obtuse marginal branch 95% stenosis, right coronary artery small and totally occluded. Thus, LCx and RCA are both occluded. Both the lateral and the inferior walls still show normal perfusion at rest. This appearance can be explained by sufficient collateral flow at rest, but insufficiency of the collateral flow during stress first manifested in the lateral wall. LAD, left anterior descending; RCA, right coronary artery. (Republished with permission of Current Science from Atlas of Cardiac Imaging, edited by Richard T. Lee, Eugene Braunwald 1998. 1st edition. Permission conveyed through Copyright Clearance Center, Inc.)

The decision to proceed with more invasive testing depends on the index of clinical suspicion (even in the absence of a positive stress test), the severity of the disease, and the concern for impending cardiac events (e.g., myocardial infarction). Invasive testing with cardiac catheterization must fall into 1 of 166 indications for appropriate use of this diagnostic tool. Catheterization remains the gold standard in the diagnosis of ischemic heart disease, although MR angiography and computed tomography (CT) angiography may someday replace diagnostic coronary angiograms. The procedure requires that a catheter be placed through a peripheral artery (either radial or femoral) and passed retrograde to the aortic root and coronary ostia, where injected contrast reveals angiographically significant lesions (Figure 25-6). Fractional flow reserve and instant wave-free ratio are techniques performed at the time of coronary catheterization that permit physiologic assessment of restricted flow by detecting a pressure drop across a lesion. Catheterization may also include measurements of pressure in the aorta and left ventricle. Left ventriculography (in which dye is injected into the left ventricular cavity to evaluate left ventricular function) is sometimes performed, and the results are reported as a global ejection fraction with additional description of regional wall motion abnormalities. If valvular lesions are suspected, more extensive pressure measurements may be required.

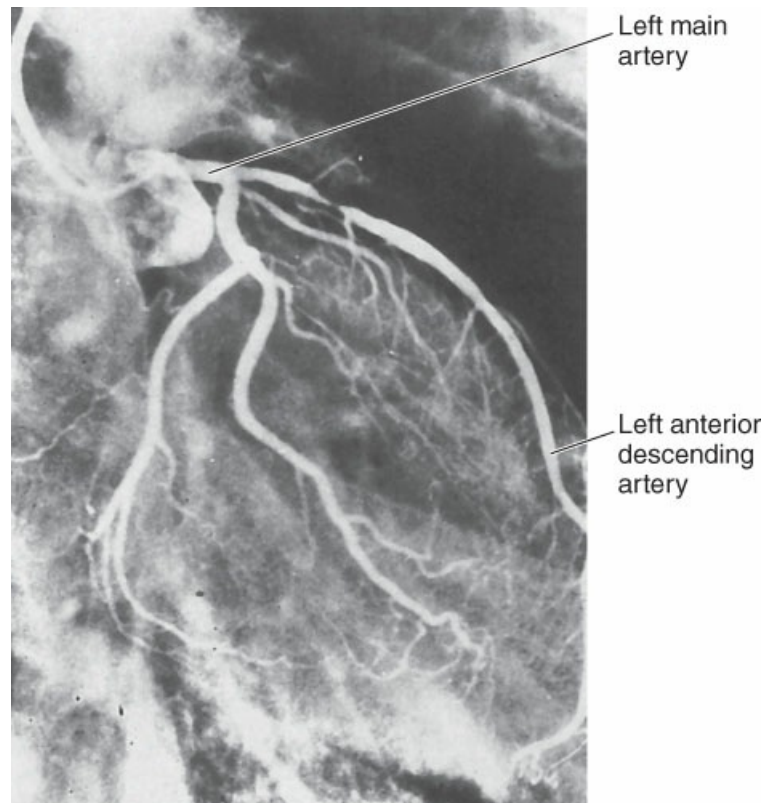

Figure 25-6 Coronary angiography showing a lesion in the proximal left anterior descending artery. (From Lawrence PF. *Essentials of Surgical Specialties*. 3rd ed. Philadelphia, PA: Lippincott Williams & Wilkins; 2007.)

Coronary anatomy is commonly discussed in terms of the two major coronary arterial systems: the left and the right coronary arteries (see Figure 25-1). The left main coronary artery divides into the LAD coronary artery and the circumflex coronary artery. The right coronary artery usually supplies a branch to the atrioventricular node and is the origin of the posterior descending coronary artery 80% to 85% of the time (right dominant system). Branches of the LAD are referred to as diagonal arteries and septal perforators. Obtuse marginal arteries are branches of the circumflex coronary artery. Obstruction of the left main coronary artery carries a significantly worse prognosis because both the circumflex and the anterior descending systems are included within its watershed. A 50% stenosis of a coronary artery visualized in two planes at angiography qualifies as a hemodynamically significant lesion. Studies of the natural history of coronary artery disease show that the prognosis worsens as the disease increases from one to three vessels, as would be expected when larger amounts of myocardium are placed in jeopardy. It is not enough, however, to denote single-, double-, or triple-vessel disease without allowing for variations in the amount of myocardium served by each vessel (i.e., myocardium at risk). For example, high-grade stenosis of a nondominant right coronary artery is not an indication for coronary revascularization, whereas high-grade stenosis of a large, dominant right coronary artery would be likely to require revascularization of some kind.

The presence of left ventricular dysfunction is significant in terms of prognosis, with and without further therapy, and may dictate treatment. When ventricular dysfunction is associated with large areas of scarred myocardium, revascularization may be of no value. However, “hibernating” myocardium that is nonfunctional

because of chronic ischemia or “stunned” myocardium that is nonfunctional because of an acute ischemic episode from which it has not recovered may benefit from revascularization and may have improved long-term outcome. Current strategies allow safe coronary revascularization for patients with a very low (20%) ejection fraction when ischemic myocardium is present.

Treatment

Three types of therapy are available to patients with ischemic heart disease: medical, percutaneous interventions, and surgery. Treatment decisions must be individualized and are based on the symptoms, the anatomy, and the risks of the selected therapy. In all patients, however, risk factor modification of lifestyle and dietary habits may be of considerable benefit, especially when coordinated with smoking cessation, cholesterol-lowering strategies, and medical regimens selected on an individual basis.

Medical Management

When the risk of impending myocardial infarction is low, medical therapy to control symptoms may be appropriate. Medical therapy includes treatment with β -blockers to minimize increases in heart rate in response to physical and emotional demands, calcium channel blockers to decrease afterload and prevent coronary spasm, and nitrates to decrease preload and dilate the vessels that supply ischemic coronary beds. In theory, only after all three modes of medical therapy have been used simultaneously and at maximally tolerated doses is a patient considered to have “failed medical therapy” and to be a candidate for another more invasive mode of treatment.

Percutaneous Interventions

Percutaneous transluminal coronary angioplasty (PTCA) is performed in a cardiac catheterization laboratory to open partially and even totally occluded coronary vessels percutaneously. In addition to PTCA, these procedures may include laser angioplasty, directed atherectomy, and the placement of intracoronary stents. With techniques similar to cardiac catheterization, a guidewire is directed across the coronary lesion under fluoroscopic control. A PTCA balloon is passed over the guidewire and across the lesion. After the balloon is inflated, it compresses the lesion against the walls of the vessel (Figure 25-7). Similarly, placement of an intracoronary stent requires that a tube-like scaffold often impregnated with anti-inflammatory medication be compressed around a PTCA balloon. Following balloon inflation, the stent remains in place to hold open the artery.

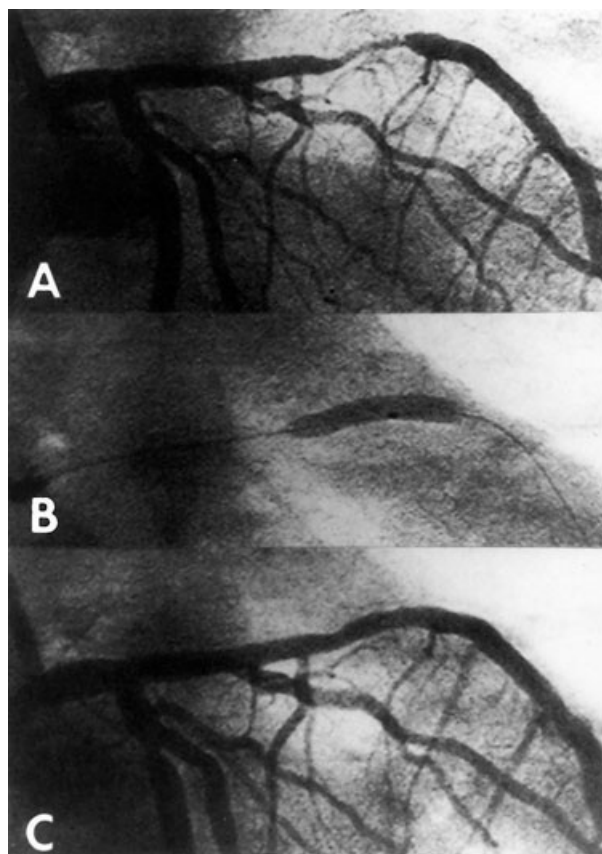

Figure 25-7 A, Narrowing of the coronary artery. B, Balloon inflated across the obstruction. C, The end result is near-normal diameter at the site of the previously obstructing lesion. (Reprinted with permission from Vogel JHK, King SB III. *Practice of Interventional Cardiology*. 2nd ed. St. Louis, MO: Mosby-Year Book; 1993:84.)

Surgical Treatment

The decision to use coronary artery bypass grafting (CABG) to treat patients with ischemic heart disease is based on the anatomy, the symptoms, and the potential risks to the patient, as well as the long-term benefits of the operation. The American Heart Association and the American College of Cardiology have developed specific guidelines for the selection of patients being considered for CABG. Certain anatomic situations alone (e.g., left main artery disease, left main equivalent, proximal LAD, and circumflex occlusions) may warrant surgery, even in the absence of symptoms, because of the large amount of myocardium in jeopardy and the recognized high mortality rate without surgical treatment (especially sudden death). Patients with stable angina that is unresponsive to medical therapy, unstable angina (e.g., pain at rest, preinfarction angina, or postinfarction angina), or double- or triple-vessel disease with diminished left ventricular function are likewise candidates for surgical intervention. In these patients, surgery usually relieves symptoms, prevents myocardial infarction, and prolongs life. In addition, concomitant CABG may be indicated for patients who undergo surgery for complications of myocardial infarction (e.g., acute mitral regurgitation, ventricular septal defect, free rupture of the heart) or those who undergo elective valve replacement procedures when critical vessel occlusions are identified preoperatively.

CABG can be performed with or without the use of the heart–lung machine. Traditionally, cardiopulmonary bypass has been used to provide a stable, bloodless field in which to perform the precise

distal anastomoses to the coronary arteries required for successful long-term results. Off-pump coronary artery bypass surgery (OPCAB) has been introduced as a method of performing CABG without the use of cardiopulmonary bypass in the hope of reducing some of the complications (especially neurologic) and the need for transfusion associated with its use. OPCAB is done through a standard median sternotomy or, in certain circumstances, via a limited thoracotomy. Once the technique has been mastered and the “learning curve” has been passed, many centers report excellent results. Long-term results, however, reveal few benefits of OPCAB when compared to CABG performed using cardiopulmonary bypass.

For some patients, the risks of surgery far outweigh its benefits. For example, patients with limited life expectancy from other diseases, the very elderly, and the physically impaired might not be surgical candidates because of associated conditions. In these cases, further medical treatment or attempts at partial revascularization with PTCA and stenting may be more appropriate. Although the benefits of CABG to patients with decreased ventricular function and double- or triple-vessel disease are well recognized, poor ventricular function adds to the mortality of patients who undergo the operation. The Society of Thoracic Surgeons Adult Cardiac Surgery Risk Calculator can be used to provide an individual assessment of CABG risk (<http://riskcalc.sts.org/stswebriskcalc>).

On the day of surgery, the patient receives preoperative medications, including prophylactic antibiotics, to minimize the risk of perioperative infection. In many cases, the morning dose of cardiac drugs is given, including aspirin and a β -blocker. Monitoring devices (Swan–Ganz catheter, CVP, arterial line) are inserted and the patient is anesthetized. Once the patient has been prepped and draped, the incision used to expose the heart (usually a median sternotomy) is performed. For almost all CABG procedures, one or both of the internal mammary arteries is harvested from beneath the chest wall. The other conduits to be used for bypasses (saphenous veins from the leg or radial artery from the forearm) are harvested simultaneously under direct vision or using endoscopic techniques to minimize the extent of the skin incisions. The patient is heparinized, and cardiopulmonary bypass is initiated with the heart–lung machine. The aorta is cross-clamped, and the heart is arrested with cardioplegia to provide a stable, bloodless field in which to perform the distal microsurgery and to protect the heart during these periods of global ischemia. Bypasses are then performed. While using surgical loupes to magnify the operative field, the surgeon makes a small opening in the native coronary artery. The size of the opening is approximately twice the diameter of the artery. The conduit used to bypass the obstruction in the coronary artery is then sutured to it. The bypass is completed by suturing the proximal end of the conduit to the aorta. The proximal end of the mammary artery, where it branches from the subclavian artery, is left intact (Figure 25-8). After the patient is weaned from the heart–lung machine, the heparin is reversed with protamine, hemostasis is obtained, and the incisions are closed. Temporary pacing wires are usually placed on the atrium and ventricle, should they be needed. Chest tubes are placed to drain blood from around the heart and from the pleural space.

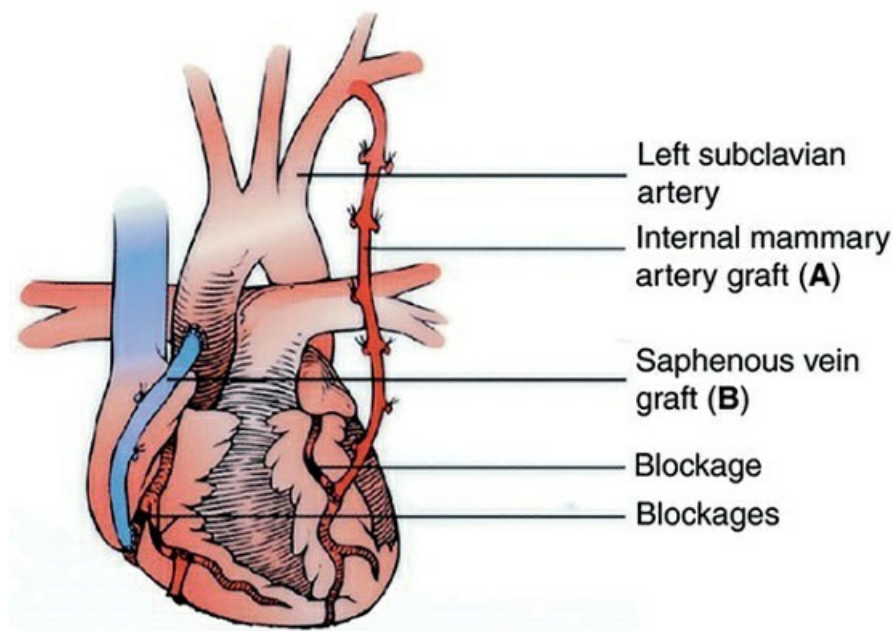

Figure 25-8 Illustration of two-vessel coronary artery bypass grafting using the left internal mammary artery (A) to the left anterior descending coronary artery and a segment of reversed greater saphenous vein (B) to the right coronary artery. (Reproduced with permission from Rosdahl CB, Kowalski MT. *Textbook of Basic Nursing*. 10th ed. Philadelphia, PA: Wolters Kluwer Health and Pharma; 2011.)

Preoperative and Postoperative Care

Most elective CABG and valve procedures are now performed with the patient admitted to the hospital on the morning of surgery. Anticipated discharge home for low-risk patients is on the fourth or fifth postoperative day. Consequently, almost all preparations are made on an outpatient basis. Other patients with acute symptoms or unstable coronary syndrome (as many as 50% in some institutions) will require surgery while in the hospital following catheterization. Regardless of their status, a complete history and physical examination is required. In addition, attention is directed to documenting the absence of associated carotid disease, which could increase the risk of stroke at the time of CABG. The finding of significant carotid stenosis may prompt pre-CABG carotid endarterectomy or a simultaneous approach to decrease the risk of perioperative stroke. The presence of suitable conduits for the procedure must be verified, especially in patients with varicose veins, a history of deep-vein thrombophlebitis, a previous operation, or severe peripheral vascular disease. The patient and the family are provided extensive education about the short- and long-term risks and benefits of the procedure, about the hospitalization itself, and about the postoperative recuperation.

Years of experience and attention to detail in the preoperative, intraoperative, and postoperative care of patients who undergo CABG have resulted in almost routine care of these patients. Many patients are extubated within hours of return to the intensive care unit. They are often transferred to a step-down unit in less than 24 hours. Early mobilization is emphasized, as are the prevention of pulmonary problems and the prophylactic treatment of atrial fibrillation (incidences of up to 40% are reported) with β -blockers or other drugs. Aspirin is prescribed to increase long-term bypass graft patency, unless contraindicated. Because of the fluid weight gained during the surgery, aggressive diuresis to return patients to their preoperative weight is emphasized. Discharge from the hospital on the fourth or fifth postoperative day is not uncommon, especially

for patients younger than 65 years who do not have associated disease.

At discharge, patients are likely to feel easily fatigued and have some minor sternal discomfort. Recovery over 4 to 6 weeks is one of gradually increasing ambulation and activity. After 6 weeks, most patients undergo a repeat stress test. If the stress test documents the absence of ongoing ischemia, most patients are enrolled in an exercise rehabilitation program for rapid reconditioning. Patients can often return to work within 6 to 8 weeks of discharge from the hospital, especially if their work is primarily sedentary. Patients whose work requires heavy physical activity may need to wait 3 to 6 months after discharge to permit the sternum to heal completely.

Postoperative Complications

Patient survival following complications that may occur after CABG is based on early recognition of problems as they develop and rapid and appropriate responses to them. Close monitoring with invasive devices (e.g., arterial line, Swan–Ganz catheter) and appropriate therapeutic interventions can prevent many complications. Monitoring of systemic blood pressure, pulmonary artery pressures, and cardiac index have made it easier to differentiate among the several major early postoperative complications. Hypotension caused by volume loss, cardiac tamponade, low peripheral resistance, or cardiac failure can be diagnosed and treated. Hypovolemia requires rapid replacement of blood volume. Signs of tamponade necessitate early return to the operating room or emergency opening of the median sternotomy incision in the intensive care unit to relieve the tamponade and to correct the source of bleeding. Low peripheral arterial resistance may require α -adrenergic agents to improve vascular tone. Myocardial failure requires treatment with inotropic agents. Inotropic agents with direct β -adrenergic effects on the heart are most appropriate and include dopamine, dobutamine, epinephrine, and norepinephrine. Phosphodiesterase inhibitors (e.g., milrinone) are also helpful agents to increase cardiac contractility while decreasing pulmonary artery resistance.

If these interventions do not reverse a low-output state caused by cardiac failure, the use of mechanical cardiovascular support may be indicated. The first tier of such support includes the intra-aortic balloon pump (IABP) and the Impella catheter (Figure 25-9). These devices reduce the cardiac work of providing adequate systemic blood flow. An IABP is normally inserted percutaneously through the femoral artery to lie in the descending thoracic aorta. A cylindrical balloon mounted on the end of the catheter is positioned just distal to the left subclavian artery. It inflates and deflates synchronously with the ECG. Inflation occurs during diastole and results in high augmented diastolic pressure that causes increased coronary blood flow. Deflation occurs just before systole, causing significant afterload reduction resulting in decreased myocardial oxygen requirements. Alternatively, the Impella catheter assists the heart by pumping blood out of the heart. The device is placed percutaneously across the aortic valve with a blood inlet portion of the catheter in the left ventricle and a blood outlet area in the ascending aorta. The device then pumps oxygenated blood from the left ventricle into the ascending aorta, where the closed aortic valve causes distal systemic perfusion.

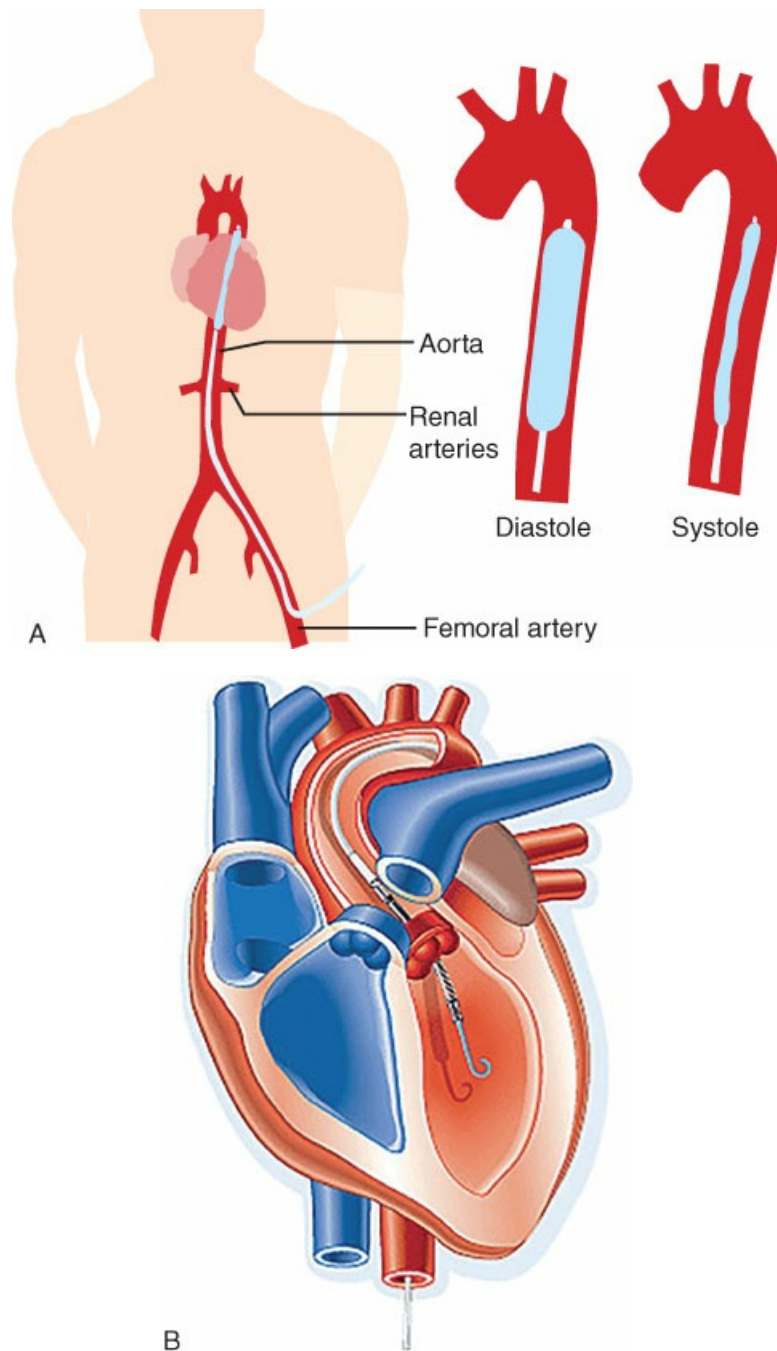

Figure 25-9 **A**, The intra-aortic balloon pump (IABP) is placed in the descending thoracic aorta. In diastole, the balloon inflates to augment coronary perfusion pressure. In systole, the balloon actively deflates to decrease afterload. **B**, The Impella (Abiomed, Inc.) uses a novel catheter-based pump motor to actively pump blood from the left ventricular inlet portion of the cannula to the aortic outlet site to augment native cardiac pump function. (**A**, Reproduced with permission from Nettina SM, *The Lippincott Manual of Nursing Practice*. 7th ed. Philadelphia, PA: Lippincott Williams & Wilkins; 2001. **B**, Reproduced with permission from Moscucci M. *Grossman & Baim's Cardiac Catheterization, Angiography, and Intervention*. 8th ed. Wolters and Kluwer Health and Pharma; 2013.)

When first-tier measures of mechanical support fail, complete support of the failing myocardium is required with a ventricular assist device. These devices assume 100% of the pumping function of the left, the

right, or both sides of the heart. The heart may recover function over time when extensive myocardial stunning occurs and sufficient time for recovery is provided. Failure to recover function within 1 week usually requires implantation of a more permanent assist device as a “bridge” to heart transplantation, if the patient meets the criteria for transplantation.

There are many potential complications in the early postoperative period. Essentially, any organ system can be affected by complications of CABG and the physiologic disruptions associated with the use of the heart–lung machine. Heart failure is only one of these complications. As in all surgical patients, infection such as pneumonia, urinary sepsis, or superficial or deep infection in surgical wounds may occur. The most catastrophic complication is mediastinitis with true infection of the mediastinum and associated osteomyelitis of the sternum. This complication requires major revision of the incision, with extensive debridement and either a repeat closure, or, more likely, closure with vascularized muscle flaps or omentum.

Although there is controversy about the significance of perioperative microembolization, clinically evident stroke occurs in 1% of all patients undergoing CABG. Stroke is usually related to unrecognized carotid stenosis, intravascular air, or particulate embolization from the aorta. Manipulation of the ascending aorta by a cross-clamp or side-biting clamp is increasingly recognized as the major source of gross neurologic damage at the time of any heart surgery. Respiratory failure may occur, especially in patients with underlying pulmonary disease, those who have received large amounts of blood products, and those who have undergone bypass for prolonged periods. Renal insufficiency or failure can occur, especially in patients with preexisting renal problems or diabetes. These patients may require temporary or permanent dialysis.

The desire to minimize the possibility of certain complications was a major motivation to explore less invasive methods of coronary revascularization, such as OPCAB, by eliminating the use of cardiopulmonary bypass. The results have been mixed but seem to demonstrate a decreased incidence of stroke (but only when aortic clamps are avoided), decreased renal insufficiency, and a decreased use of blood and blood products. Minimally invasive approaches have been applied to CABG and valve replacement to limit incision size, while using standard techniques of bypass and cardioplegia. Robotic techniques and the use of other specially developed instruments have seen increasing use to potentially provide decreased pain, less bleeding, shorter recovery time, and decreased incidence of wound infection.

Prognosis

Although CABG produces excellent results, many factors contribute to operative mortality and morbidity. At most major centers, the mortality rate for all patients who undergo CABG is 2% to 4%. Survival rates of 95%, 88%, 75%, and 60% at 1, 5, 10, and 15 years, respectively, are reported. Freedom from angina is reported as 95%, 83%, 63%, and 37% at 1, 5, 10, and 15 years, respectively. Freedom from myocardial infarction approaches 99%, 96%, 85%, and 64% at 1, 5, 10, and 15 years, respectively.

The importance of the conduit used for revascularization appears to be of crucial importance for the long-term benefits of surgery. The most common conduit used is the greater saphenous vein. The patency of this vein varies from 50% to 70% at 10 years. The internal thoracic artery (internal mammary) has a much better patency (>90% at 10 years) and has resulted in improved survival. In addition, the reoperation rate is halved (from 10%–15% to 5%–10%) within the first 10 postoperative years when at least one mammary artery is used. Because of the apparent benefit of using an arterial conduit, many investigators have attempted to use other

arteries, including both internal mammary arteries and the radial artery. Early results appear favorable, but no long-term studies have been completed to verify their benefit and long-term patency.

VALVULAR HEART DISEASE

Because there is no ideal valve replacement prosthesis, all decisions about surgical intervention in patients with valvular heart disease must be made carefully. As such, the inherent advantages and disadvantages of each particular type of prosthetic device must play a role in this decision. The natural history of the disease and the risks associated with the surgical procedure must also be carefully considered. In some cases, methods of valvular repair rather than replacement have excellent long-term results, and as a result, earlier intervention may be indicated.

AORTIC VALVE DISEASE

The etiology of aortic valvular disease is varied. Isolated aortic stenosis usually occurs because of progressive degeneration and calcification of a normal trileaflet valve resulting in reduced valve area. Congenitally bicuspid aortic valves, however, are particularly prone to develop early stenosis caused by calcification. The disease is progressive and frequently clinically silent until symptoms begin to develop as the degree of obstruction to left ventricular outflow increases. The left ventricle concentrically hypertrophies to overcome outflow obstruction. Eventually, however, the ventricle begins to dilate, and signs of congestive heart failure develop. The onset of symptoms (i.e., angina, heart failure, syncope) portends a poor prognosis without surgical intervention. The mortality rate approaches 100% within 3 to 5 years of the onset of symptoms. Congestive heart failure is the poorest prognostic sign, and the presence of all three symptoms should lead to prompt evaluation and surgery.

Aortic regurgitation can be an even more indolent disease, without the development of significant symptoms, even in the presence of massive cardiac enlargement. Volume overload of the ventricle associated with regurgitation causes dilation of the ventricle and significant cardiomegaly. Causes of aortic regurgitation include aortic annular dilation and valvular damage from bacterial endocarditis. Acute regurgitation related to aortic dissection or acute bacterial endocarditis is poorly tolerated and can lead to fulminant heart failure and death without early or even emergent treatment. Symptomatic patients with severe aortic regurgitation should be offered surgical treatment. Likewise, surgery should be offered to asymptomatic patients with cardiomegaly, especially if there is progression with medical management. The mortality rate associated with aortic valve replacement is closely related to the degree of ventricular dysfunction present at the time of surgery. Echocardiogram is the ideal noninvasive measurement tool used to follow patients with aortic disease and to pinpoint timely surgical intervention.

Transcatheter aortic valve replacement (TAVR) is an alternative, catheter-based procedure for treating aortic valve stenosis (Figure 25-10). Performed as a percutaneous or minimally invasive surgical procedure, a catheter is advanced through a peripheral artery to the ascending aorta and placed across the diseased aortic valve. The device includes a bioprosthetic aortic valve in a stent that is collapsed against the catheter. The valve is deployed into the native stenotic aortic valve by actively expanding a balloon or by releasing a self-expanding type of valve. Once deployed, the native aortic valve is opened against the wall of the aortic root with a fully functional valve in the center. Originally designed for nonoperative patients, the procedure has

gained widespread and rapid adoption and now appears safe and effective for even moderate risk candidates. Long-term studies of structural valve deterioration and residual aortic insufficiency will ultimately define the appropriate application for this technology.

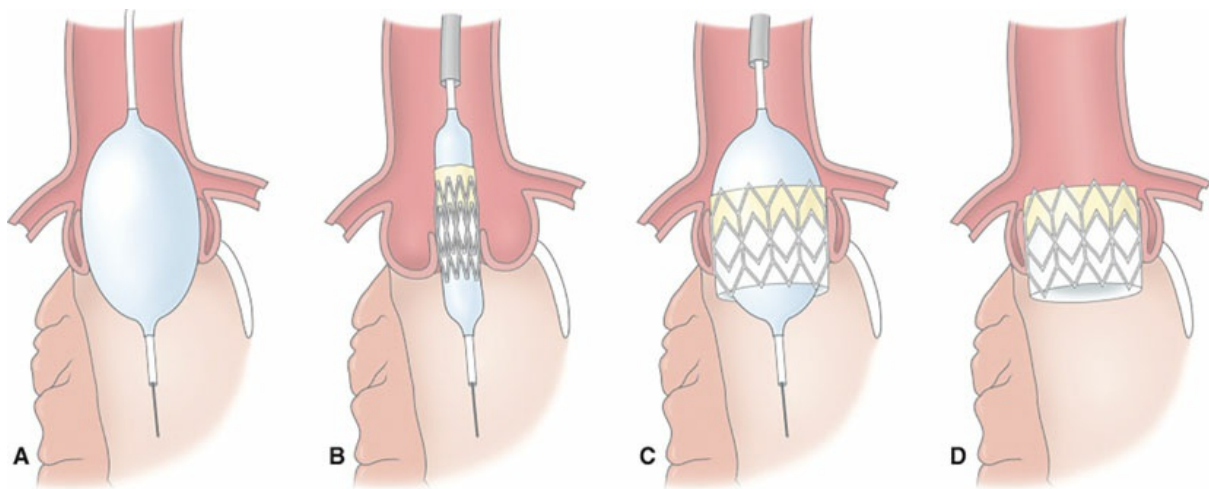

Figure 25-10 Procedure for transcatheter aortic valve replacement (TAVR). A, Balloon aortic valvuloplasty. B, TAVR catheter positioned across the native stenotic aortic valve. C, The fully inflated TAVR balloon and stent expanded within the aortic valve orifice. D, The completed deployment of the TAVR valve. (Reproduced with permission from Timby BK, Smith NE. *Introductory Medical-Surgical Nursing*. 12th ed. Philadelphia, PA: Wolters and Kluwer Health and Pharma; 2017.)

MITRAL VALVE DISEASE

Chronic mitral regurgitation is caused predominantly by myxomatous degeneration of the mitral leaflets, previous myocardial infarction, or endocarditis. Acute fulminant mitral regurgitation can be related to myocardial infarction, rupture of the papillary muscle, or acute bacterial endocarditis with valve disruption. These conditions may require lifesaving emergency valve surgery. Mitral regurgitation can lead to signs of pulmonary hypertension, atrial arrhythmia, and left and right heart failure. In mitral regurgitation, the left ventricle may sustain damage as a consequence of associated volume overload. This regurgitant fraction of left ventricular ejection into the low-resistance left atrium may lead to gross underestimation of left ventricle systolic function when using ejection fraction. Patients with severe dysfunction of the left ventricle face a very high operative mortality rate and a poor prognosis, even when the operation is successful.

All patients with mitral valve disease (except perhaps those with end-stage mitral regurgitation) should be offered surgical intervention once symptoms of heart failure develop or the left ventricle shows signs of decompensation. When repair of the mitral valve (mitral annuloplasty, leaflet resection, chordal repair, etc.) is believed to be technically possible, earlier intervention may be indicated. Currently, catheter-based mitral valve repair and replacement devices are under clinical investigation to provide percutaneous or minimally invasive solutions for mitral valve disease.

TRICUSPID VALVE DISEASE

Until recently, isolated disease of the tricuspid valve was uncommon; however, endocarditis of the tricuspid valve as a result of IV drug abuse has recently reached epidemic proportions. In early or less destructive forms of infection, these valves can be repaired but often require bioprosthetic replacement. Formerly, most patients developed tricuspid regurgitation secondary to pulmonary hypertension associated with left heart failure or left-sided valve dysfunction, which results in dilatation of the tricuspid annulus. Annuloplasty of the tricuspid valve, a procedure in which the dilated annulus is reduced to a normal circumference, in conjunction with repair or replacement of the left-sided valves, remains the procedure of choice in such circumstances.

VALVE REPLACEMENT PROSTHESES

Mechanical prostheses are made of pyrolytic carbon, metal, and cloth. Bileaflet valves dominate the market because of their low profile and relatively low thrombogenicity (Figure 25-11A). The leaflets of these valves are made of pyrolytic carbon, and the housings are made of titanium. They may not be visible on chest x-ray unless they are made lucent by metallic rings or other material added to the pyrolytic carbon. These foreign and thrombogenic valve constituents necessitate lifelong anticoagulation.



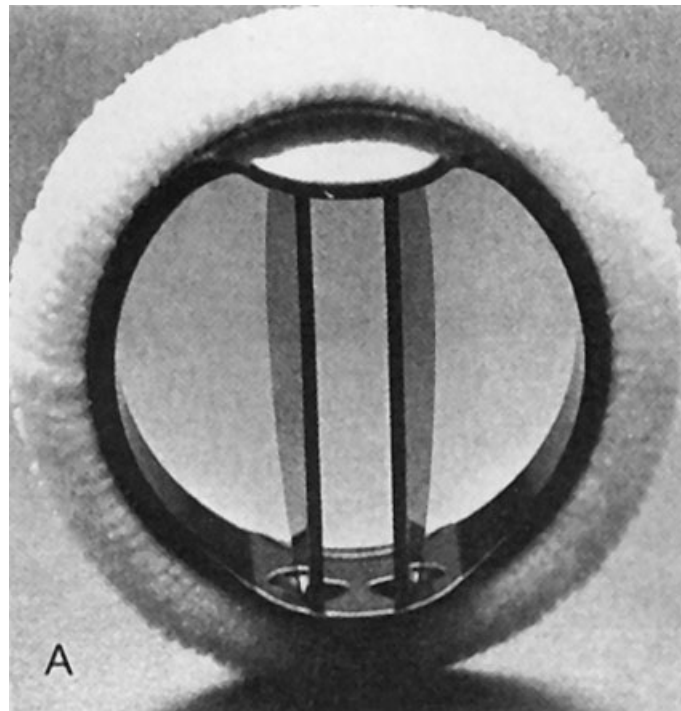

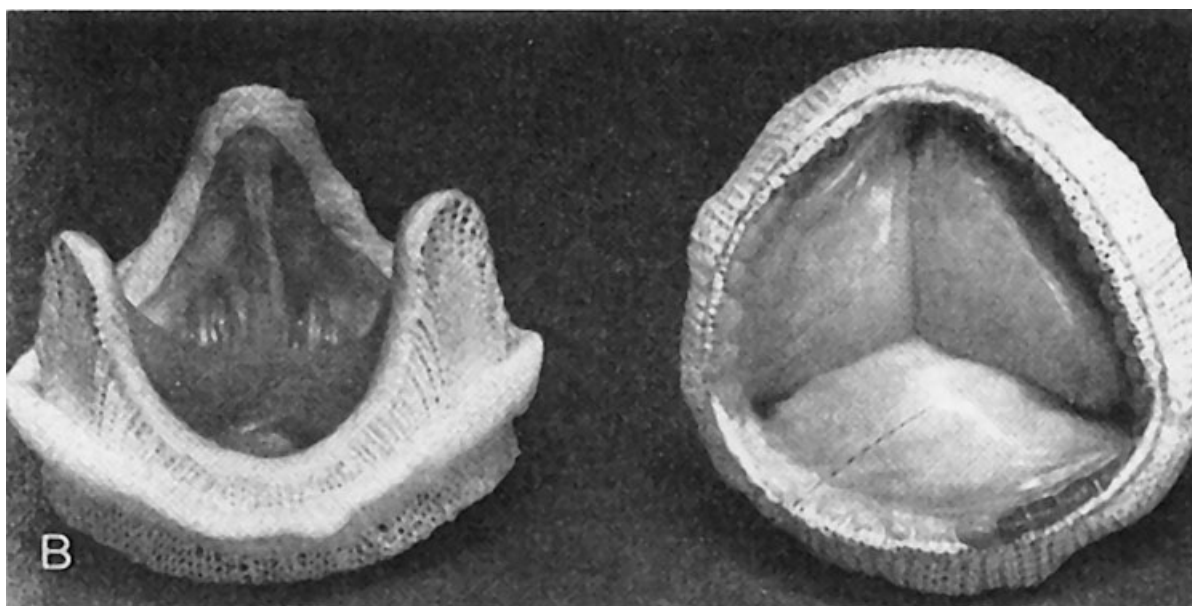

Figure 25-11 Valve prostheses. **A**, Mechanical bileaflet valve. **B**, Porcine bioprosthetic valve. (From Lawrence PF. *Essentials of Surgical Specialties*. 3rd ed. Philadelphia, PA: Lippincott Williams & Wilkins; 2007.)

Bioprostheses are either xenografts or homografts. Xenografts are made from the aortic valve of a pig or the pericardium of a pig or cow (Figure 25-11B). They are either mounted on a metal stent for suturing or inserted freehand into the aortic root. All xenografts are treated with chemicals such as glutaraldehyde to render the tissue nonimmunogenic and to sterilize the tissue before packaging. Homografts are harvested from cadavers within 24 hours of death. The ascending aorta and aortic valve are removed as a unit. They are then sterilized and frozen for storage (cryopreserved). They are thawed later for an isolated valve or root replacement of the aorta. Autografting an autologous pulmonary valve into the aortic position (Ross procedure) with homograft replacement of the pulmonic valve is an option, especially in younger adults and children. Insertion of homografts and autografts is technically more challenging than that of mechanical valves or stent-mounted xenografts.

Each type of valve has advantages and disadvantages (Table 25-2). Mechanical prostheses are the most durable and rarely require replacement for structural dysfunction. However, valve closure may be audible and thus disturbing to the patient. They uniformly require anticoagulation, usually with warfarin (Coumadin). Lower levels of anticoagulation have been used in recent years without an increase in the risks of thromboembolism in an effort to decrease the rate of anticoagulant-associated hemorrhage. These patients currently suffer bleeding complications in the range of 1.5% to 7%/patient-year and thromboembolic rates of 2% to 3.5%/patient-year.

TABLE 25-2 Comparison of Prosthetic Heart Valves

	Mechanical Valves	Bioprosthetic Valves
Durability	++	±
Thromboembolism	-	+
Obstruction in small sizes	+	-

Calcification with age	+	-
Calcification with dialysis	+	-

+, *valve compares favorably*; -, *valve compares unfavorably*.

Xenografts normally do not require anticoagulation in the aortic position, but their durability is lower, especially in younger patients and those with renal failure. Autografts and homografts have somewhat intermediate durability. They offer low thrombogenicity and have the lowest incidence of prosthetic endocarditis. Historically, patients under 60 years of age were counseled to have a mechanical prosthesis implanted unless anticoagulants are contraindicated. Older patients, especially those with a life expectancy of 20 years or less, were offered a xenograft or homograft. Since the advent of TAVR, however, bioprosthetic valves are more frequently chosen even in younger patients. Early results show that a TAVR valve can be safely and effectively deployed into a failing bioprosthetic aortic or mitral valve. This strategy allows younger patients to avoid the anticoagulation required of a mechanical valve in exchange for a second procedure (TAVR) in the future when the biologic valve begins to structurally deteriorate.

Valve replacement is not curative; it merely substitutes one disease (the problems associated with the prosthesis) for another (the diseased valve itself and the secondary physiologic derangement of the heart). Common sequelae of valve replacement are thromboembolism (2% to 6%), mechanical failure (including valve thrombosis if inadequately anticoagulated), prosthetic endocarditis (1% to 2%), and bioprosthetic deterioration (30% at 10 years). The newest generation of bioprostheses seem to last longer before deterioration. In contrast to valve replacement, valve repair (when properly performed) is safe, effective, and durable, especially for mitral stenosis and regurgitation.

ANTIBIOTIC PROPHYLAXIS FOR THE PREVENTION OF BACTERIAL ENDOCARDITIS

Deciding on antibiotic prophylaxis for patients with heart disease is complex, and the decision is tailored to individual patient risk factors. It is unclear whether antibiotic prophylaxis is completely effective in preventing endocarditis. It is also unclear how many patients are at risk for endocarditis with bacteremia and which regimens are most effective. Theoretically, transient bacteremia can occur after tooth extraction, periodontal surgery, tooth brushing, urologic manipulation, endoscopic procedures on the bronchial and GI systems, and normal obstetric delivery.

Because of the complexity of this problem, the American Heart Association (AHA) has published guidelines for the prevention of bacterial endocarditis. In 2017, the AHA and American College of Cardiology (ACC) published a focused update to their previous guidelines. These guidelines support infective endocarditis premedication for a relatively small subset of patients (Table 25-3). This recommendation is based on a review of scientific evidence, which showed that the risk of adverse reactions to antibiotics generally outweighs the benefits of prophylaxis for many patients who would have been considered eligible for prophylaxis in previous versions of the guidelines.

TABLE 25-3 Patients at Increased Risk for Developing Endocarditis

Prosthetic valve

History of endocarditis
Congenital heart or heart valve defects
Hypertrophic cardiomyopathy
Heart transplant

DISEASES OF THE GREAT VESSELS

ANATOMY

The aorta is the main conduit and reservoir of oxygenated blood. As a muscular artery, it is composed of three layers: the intima or the innermost layer composed of a single endothelial cell layer; the media or middle layer composed of elastin, collagen, and smooth muscle cells (the thickest layer); the adventitia or the outermost layer composed of loose connective tissue and vasa vasorum. Whereas the elasticity of the aorta is attributed to the media, the tensile strength of the vessel arises from the adventitia. The vasa vasorum is the arcade of vessels that supply blood to the aortic wall.

The thoracic aorta comprises the aortic root, aortic arch, and the descending aorta. The aorta traverses the mediastinum from the aortic valve cephalad, arches posterolaterally, and descends through the thorax along the vertebral column outside the pleura. It passes through the diaphragm and enters the abdominal cavity. The vessels that originate from the arch are designated as the great vessels. The vessels are the innominate artery (also known as the brachiocephalic artery), which bifurcates into the right subclavian and right common carotid arteries (CCAs) at the base of the neck. The other branches are the left CCA and the left subclavian artery.

PATHOPHYSIOLOGY

The origins of the vessels as well as the arch can demonstrate anatomic variability, which can be both congenital and acquired. As stated above, the innominate artery bifurcates into the right CCA and the right subclavian artery. When the left CCA originates from the innominate as well, it is termed a bovine origin of the left CCA, or a bovine arch. This is seen in 7% to 20% of the population. Another encountered variation is a separate origin of the left vertebral artery off the aortic arch. The left vertebral artery is typically identified between the origins of the left CCA and the left subclavian artery. This is noted in approximately 0.5% to 6% of individuals. Another rare congenital anomaly is a separate origin of the right subclavian artery. The aberrant right subclavian artery usually arises just distal to the left subclavian artery and crosses in the posterior portion of the mediastinum on its way to the right upper extremity. Occasionally leading to dysphagia, a course of the artery behind the esophagus is seen in 80% of these cases, between the esophagus and the trachea in 15%, and anterior to the trachea or main stem bronchus in 5%.

Atherosclerosis

Atherosclerosis contributes to diseases of the thoracic aorta. It can affect the ascending aorta, the arch, the descending aorta, or the great vessels. Atherosclerosis affects the intima and media layers of the aorta, which can cause aneurysm formation or dissection. Progression of aortic atherosclerotic disease is associated with

conventional cardiac risk factors of hypertension, hyperlipidemia, smoking, and hyperglycemia. The development of complex atherosclerotic plaque can lead to embolization (portions of the plaque breaking off) or occlusion, resulting in cerebrovascular (e.g., stroke) or peripheral arterial occlusive events (e.g., mesenteric ischemia or extremity ischemia).

Aortitis

Aortitis is an inclusive term ascribed to inflammation of the aorta. The cause of this inflammation may be the result of infectious or noninfectious causes. The noninfectious causes often encountered are giant cell arteritis (GCA) and Takayasu arteritis (TA).

Giant Cell Arteritis

GCA is the most common of the systemic vasculitides. The diagnosis of GCA should be considered in a patient over the age of 50 years who complains of or is found to have one of the following symptoms or signs: (1) new headaches; (2) abrupt onset of visual disturbances (e.g., transient monocular visual loss); (3) jaw claudication; (4) unexplained fever, anemia, or other constitutional symptoms and signs; and (5) high erythrocyte sedimentation rate and/or high serum C-reactive protein (CRP). Temporal artery biopsy remains the traditional gold standard for the diagnosis of GCA, although the use of ultrasound color Doppler is demonstrating some promise as an alternative to the diagnosis of GCA in place of biopsy. Recommended treatment in patients in whom GCA is not complicated by symptoms or signs of ischemic organ damage (e.g., visual loss), prednisone is initiated and the addition of low dose aspirin (81 to 100 mg/day). The prednisone may require adjustment over time to achieve control of symptoms. Once achieved, the medication can be gradually reduced over time. An association has been found between a history of GCA and the development of aortic aneurysm, particularly thoracic aortic aneurysm, as a manifestation of extracranial involvement. Patients treated for GCA have a 17-fold increase in the incidence of thoracic aortic aneurysm compared with age- and sex-matched control patients. Eighteen percent of patients with GCA and aortic aneurysm are diagnosed with thoracic aortic aneurysm at the time of diagnosis in this population, whereas most develop aneurysms during follow-up at a median of 5.8 years after the initial diagnosis.

Takayasu Arteritis

TA is a large-vessel vasculitis that primarily affects the aorta and its primary branches. The pathogenesis of TA is poorly understood. TA is an inflammatory disorder of the aorta that typically affects women younger than 40 years. Its prevalence is higher in Asian and African populations than in those of European or North American descent. A subacute inflammatory phase of the illness is demonstrated by constitutional symptoms. The signs and symptoms associated with TA are claudication of the extremities, decreased pulsation of one or both brachial arteries, difference of at least 10 mm Hg in systolic blood pressure between arms, bruit over one or both subclavian arteries or the abdominal aorta, and evidence on arteriography or CT angiography of narrowing or occlusion of the entire aorta, its primary branches, or large arteries in the proximal upper or lower extremities, not due to arteriosclerosis, fibromuscular dysplasia, or other causes. Treatment is corticosteroids. For occlusive lesions not responsive to steroids, surgical bypass or endovascular stenting is warranted.

Connective Tissue Disorders

Marfan syndrome (MFS) is one of the most common inherited disorders of connective tissue disease. It is an autosomal dominant condition with a reported incidence of 1 in 3,000 to 5,000 individuals. There is a comprehensive variety of clinical severity associated with MFS, which is beyond the scope of this chapter; however, many clinicians view MFS in terms of classical findings of ocular, cardiovascular, and musculoskeletal abnormalities, but manifestations also include involvement of the lung, skin, and central nervous system. Most patients with the typical Marfan phenotype harbor mutations involving the gene (*FBN1*) encoding the connective tissue protein fibrillin-1. The mutation affects the microfibrils in the aortic wall, which are weakened and are associated with defects in the collagen microarchitecture. This change in structure can eventually cause progression to aneurysm formation and dissection.

Aneurysms occurring in the ascending aorta, involving at least the sinuses of Valsalva, aortic regurgitation, and dissection are the major contributors to morbidity and mortality in the MFS population. Dissection generally begins just above the coronary ostia and can extend the entire length of the aorta. Ten percent of dissections begin distal to the left subclavian.

An important question has been the timing of aortic root surgery to prevent expansion leading to dissection and aortic regurgitation. An aortic dilatation beyond 40 mm is now the indication for surgery. Often the entire aortic root has to be replaced and the coronary arteries reimplanted. In cases of mitral valve insufficiency, a mechanical prosthesis is often placed given the young age of these patients at presentation. The use of β -blockers and angiotensin-converting enzyme inhibitors has been suggested in the literature to delay aortic dilatation.

Aortic dissection is the most common cause of premature death; however, the prognosis of individuals with MFS has improved significantly over the years. Early diagnosis and use of aortic imaging, β -blockers, and elective aortic root repair have all contributed to prolong survival with average life expectancy into the seventies.

Blunt Aortic Injury

Blunt aortic injury (BAI) from trauma usually occurs because of deceleration injuries, most often as a result of motor vehicle accidents. Many patients die at the scene because of rapid exsanguination. However, 20% of individuals who suffer BAI survive long enough to be treated. The most common site of thoracic aortic injury occurs at the isthmus just distal to the left subclavian artery at the insertion of the ligamentum arteriosum. Tears just above the aortic valve are almost uniformly fatal. Other sites that can be involved are the transverse arch, proximal ascending aorta, and descending aorta just proximal to the diaphragm. The shearing force of sudden deceleration leads to transection of intimal and medial layers, and the aorta is often held together by a thin layer of adventitia and mediastinal tissues.

Approximately 5% of patients develop chronic false aneurysms, also known as pseudoaneurysms. Chronic pseudoaneurysms may be identified months to years later, as they expand. Although pseudoaneurysms may not have immediate physiologic consequences, a heightened awareness of the possibility of aortic disruption is needed when treating patients with a history of traumatic injury. Knowledge of the mechanism of injury is important. History of a decelerating injury or a fall from a great height should prompt a search for the injury

as soon as possible. (Traumatic aortic rupture is also covered in Chapter 9.)

Clinical Presentation and Evaluation

Many patients with BAI have multiple system injuries. There are no symptoms or clinical signs of sufficient sensitivity to accurately clinically diagnose BAI. Therefore, a high index of suspicion is necessary when treating this population, because failure to recognize BAI subjects patients to the high mortality rates associated with nonoperative treatment.

Physical examination of a patient with BAI may include signs of significant chest wall trauma such as a seat belt or steering wheel imprint. Other clinical findings may be cardiac or interscapular murmur or left subclavicular hematoma. Upper extremity hypertension, also known as pseudocoarctation, or bilateral femoral pulse deficit (as a result of intimal or luminal obstruction), can also be a sign of aortic injury or rupture.

Chest x-ray remains an important initial screening tool. Radiologic findings on a supine anterior–posterior portable chest x-ray include widening of the mediastinum to more than 8 cm (upright > 6 cm) at the level of the aortic knob, a left apical pleural cap (indicating the presence of an extrapleural mediastinal hematoma at the apex of the left hemithorax), loss of the contour of the aortic knob and aortopulmonary window, depression of the left mainstem bronchus, rightward deviation of a nasogastric tube (indicating displacement of the esophagus), and wide left paravertebral stripe.

All of these findings on chest x-ray indicate the presence of a mediastinal hematoma and are not specific for great vessel injury. The trauma surgeon must distinguish between great vessel injury, which requires immediate treatment, and mediastinal hematoma of another cause. Mediastinal hematoma is largely the result of injury to small arteries and veins in the mediastinum. When BAI is suspected, further imaging is needed to definitively identify or exclude BAI.

Angiography for many years was considered the gold standard for the diagnosis of BAI. However, CT of the chest has supplanted it to become the diagnostic test of choice. Chest CT is a highly sensitive and specific test for BAI. Thoracic aortography is no longer routinely used to identify BAI because it is invasive and can be associated with delays.

Findings on chest CT indicative of BAI are intimal flap, luminal filling defect, aortic contour abnormality, periaortic hematoma, pseudoaneurysm, contained rupture, vessel wall disruption, and active extravasation of intravenous contrast from the aorta. As a result of high-resolution imaging offered by multidetector CT, subtle arterial injuries that may have been previously undetected are being identified more frequently. This has led to aortic injury grading to aid in managing patients on the basis of the grade of injury. There are four types of aortic injury: type I, which is an intimal tear; type II, which is an intramural hematoma; type III, which is a pseudoaneurysm; and type IV, which is aortic rupture (e.g., periaortic hematoma, free rupture).

Management

The approach to management of the patient with BAI has changed significantly over the past several years. The decision on how to treat patients with BAI depends on the hemodynamic status of the patient, grade of aortic injury, and the presence of other injuries and medical comorbidities.

Prior to the use of high-resolution multidetector CT scans of the chest, all patients with BAI were consistently taken to the operating room for open surgical repair when the injury was identified. With improved imaging, a grading system for BAI has been designated and accurately identifies a subgroup of lower

grade injuries that do not require intervention. Contemporary studies, consisting primarily of retrospective reviews, support conservative management of minor BAI, delayed repair of contained thoracic aortic injury in the face of multiple other injuries, and preference for thoracic aortic stent-grafting rather than open surgical repair, when anatomically feasible.

The following represents recommendations for the type of BAI identified. Type I injuries with limited aortic injury can be managed nonoperatively with heart rate and blood pressure control and serial imaging. Types II, III, and IV injuries warrant repair, whether immediate or delayed. Outcomes of untreated thoracic aortic rupture are poor. Prior to intervention, appropriate management of blood pressure and heart rate is needed. Delayed repair may be appropriate for patients who are hemodynamically stable, particularly if the patient has severe concomitant injuries.

Repair of BAI injury can be performed using open or most commonly endovascular techniques. Open repair involves primary repair of the aorta or replacement of the diseased aortic segment with a tube prosthetic graft through a thoracotomy incision. Endovascular thoracic aortic repair involves the placement of modular covered stent-graft components that are delivered via the iliac or femoral arteries to line the thoracic aorta and exclude the injury from the circulation.

Degenerative Disease: Aortic Dissection

Pathophysiology

Acute aortic dissection is a catastrophic event, and without appropriate recognition and prompt treatment, it carries greater than 90% mortality. The primary etiology is the separation of the layers of the aortic wall that originates at a site known as the entry tear. The dissection occurs into the media, functionally separating the intima from the adventitia. The “false lumen” forms between the intima and the adventitia and becomes pressurized. Since the adventitia is stronger than the intima, the “true lumen” becomes compressed. This compression may result in antegrade and/or retrograde propagation and compromise perfusion, leading to end-organ ischemia. Intimal rupture may occur into the aortic lumen or externally into the pericardium or mediastinum. External rupture often results in fatal cardiac tamponade.

Diseases that weaken the aortic wall predispose patients to dissection. The underlying pathogenesis is an abnormal aortic intima caused either by hemorrhage into atherosclerotic plaques or by cystic medial degeneration of the vessel caused by a connective tissue disorder (e.g., MFS and Ehlers-Danlos syndrome).

Anatomy and Classification

There are two common classifications that are used worldwide: Stanford and DeBakey. Both classification systems depend on the anatomic location of the dissection with the takeoff of the left subclavian artery used as the distal extent of the aortic arch. According to the Stanford University classification, all dissections that involve the ascending aorta, regardless of origin, are considered type A. Dissections that are confined to the descending thoracic aorta, distal to the left subclavian artery, are classified as type B. The DeBakey system categorizes dissections based on the origin of the intimal tear and the extent of dissection. Aortic dissections involving the ascending and descending aorta and the arch are type I. Dissections confined only to the ascending aorta are type II. Aortic dissections that originate and propagate distal to the left subclavian artery are type III (IIIa is limited to the descending thoracic aorta and IIIb extends below the diaphragm) (Figure

25-12).

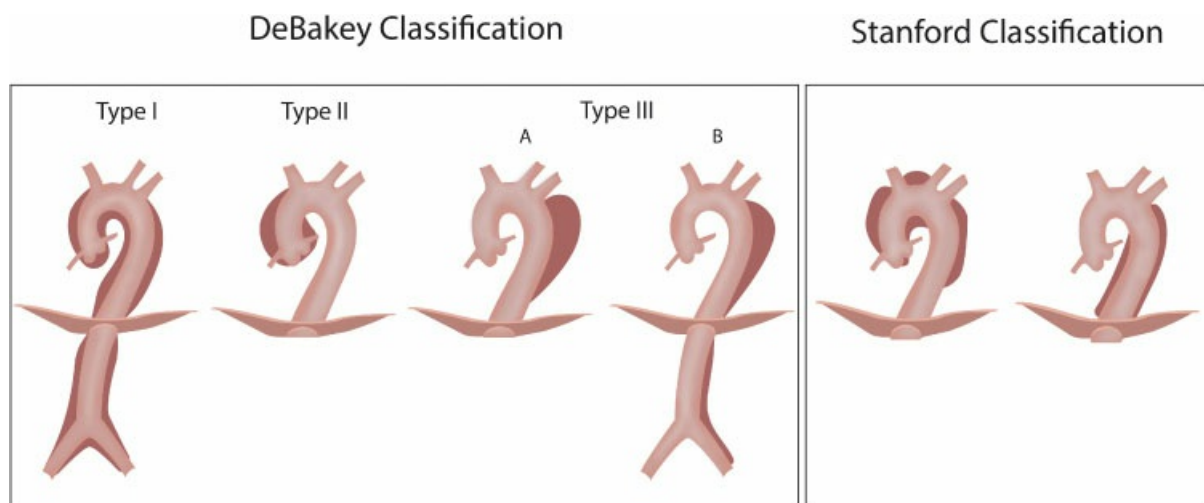

Figure 25-12 Schematic illustration comparing the Stanford classification and DeBakey classification. (Illustration by Alexandra Wedro.)

“Acute” dissections are those that present within 14 days or less, whereas “chronic” dissections describe those present for more than 2 weeks. Acute Stanford A dissections account for more than 60% and are considered surgical emergencies requiring immediate operation.

Clinical Presentation and Evaluation

The classic presentation is acute, severe, “tearing or ripping” chest pain radiating to the back and flanks. This pain may be described as the “worst pain imaginable” and is often confused with coronary ischemia. Careful history can help to differentiate between the chest pressure of angina and the tearing pain of aortic dissection. Dissection may be accompanied by symptoms of end-organ ischemia such as syncope, stroke, coronary ischemia, abdominal pain, oligo-anuria, lower extremity ischemia, paresis, or paraplegia.

Physical exam findings of hypotension, muffled heart sounds, and jugular vein distension is known as Beck’s triad and is pathognomonic of cardiac tamponade. Pulse differentials between the arms and/or the legs, bloody diarrhea, hemiparesis, and abdominal tenderness are other diagnostic clues that are observable on physical examination.

While a normal ECG and abnormal chest x-ray that shows widened mediastinum may help in differentiating dissection from myocardial infarction, the diagnosis is most commonly made by computed tomography angiography (CTA) or transesophageal echocardiography (TEE). TEE, when readily available, can identify the proximal entry tear and its origin. It is also effective in differentiating type A and type B dissections and can assess cardiac function without the use of contrast or ionizing radiation (Figure 25-13). CTA, however, has the advantage of being readily available in most emergency rooms and is less operator dependent. It can also identify rupture, end-organ ischemia, the extent of distal dissection, and the relative size of the true and false lumens. For this reason, CTA has become the most expeditious and useful modality to diagnose aortic dissection (Figure 25-14).

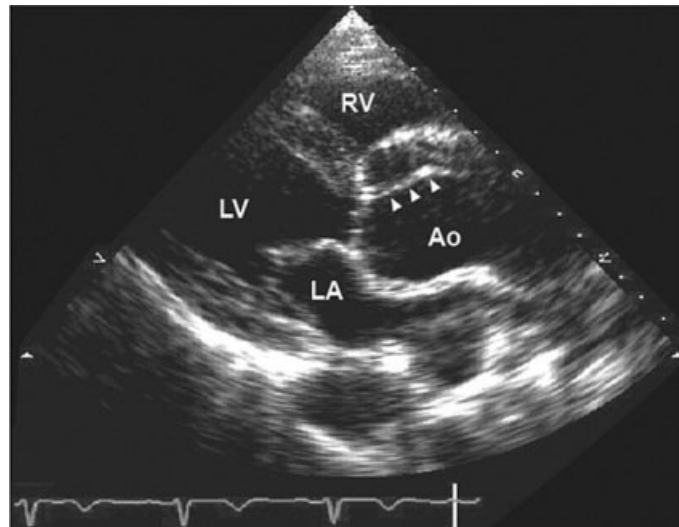

Figure 25-13 Transesophageal echo evidence of ascending aortic dissection (ASC AO). FL, false lumen, TL, true lumen. (Reprinted with permission from Eidem BW, O'Leary PW, Cetta F. *Echocardiography in Pediatric and Adult Congenital Heart Disease*. 2nd ed. Philadelphia, PA: Wolters Kluwer Health; 2015.)

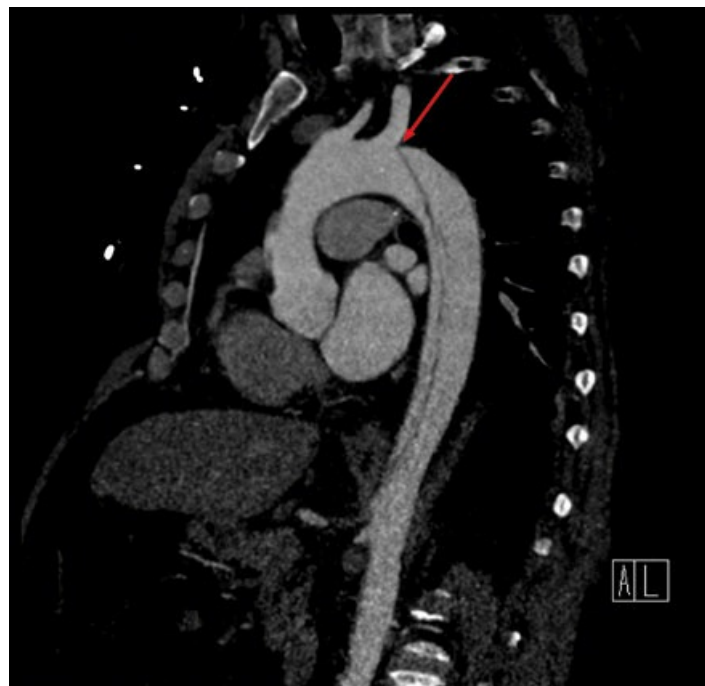

Figure 25-14 Computed tomographic scan with intravenous contrast showing dissection to the level of the iliac bifurcation.

Treatment

Medical management is critical for all patients with acute aortic dissection, whether or not surgery is performed. Initial management is focused on strict blood pressure and heart rate control. Beta-adrenergic antagonists should be administered initially to reduce the rate of change of blood pressure ($\Delta P/\Delta t$) and the shear forces on the aortic wall. Target heart rate should be maintained around 60 to 80 beats/minute, with a target systolic blood pressure of 100 to 120 mm Hg. These targets may be lowered if the patient's symptoms

persist, as long as adequate perfusion is maintained, judged by urine output and mentation.

Aortic dissection involving the ascending aorta is a lethal condition if surgical intervention is not performed early. The current best practice guidelines for type A dissection repair involve ascending aortic replacement and open distal anastomosis (hemiarch) under circulatory arrest with varying degrees of hypothermia and selection of cerebral protection techniques, including antegrade or retrograde cerebral perfusion, or deep hypothermia alone. The goals of surgical management are to prevent or treat rupture and/or ischemia from vessel malperfusion. The operative mortality rate is 5% to 20% and is highest when the tear originates in the aortic arch. Hybrid endovascular techniques involving ascending aortic replacement, arch de-branching and antegrade endovascular stent deployment are showing some promising results that may reduce mortality and improve morbidity.

Medical management of uncomplicated type B dissection with antihypertensive therapy remains the preferred treatment. Surgical repair is reserved for those who develop complications such as rupture or malperfusion. Thoracic endovascular aortic repair (TEVAR) has largely replaced open surgery. The endovascular graft seals the entry tear and most likely causes false lumen thrombosis, restoring distal perfusion through the true lumen. TEVAR has improved early mortality and morbidity rates for patients presenting with complicated type B dissection. The role of TEVAR in patients presenting with acute and subacute uncomplicated type B is less clear and is currently under investigation in new trials (Figure 25-15).



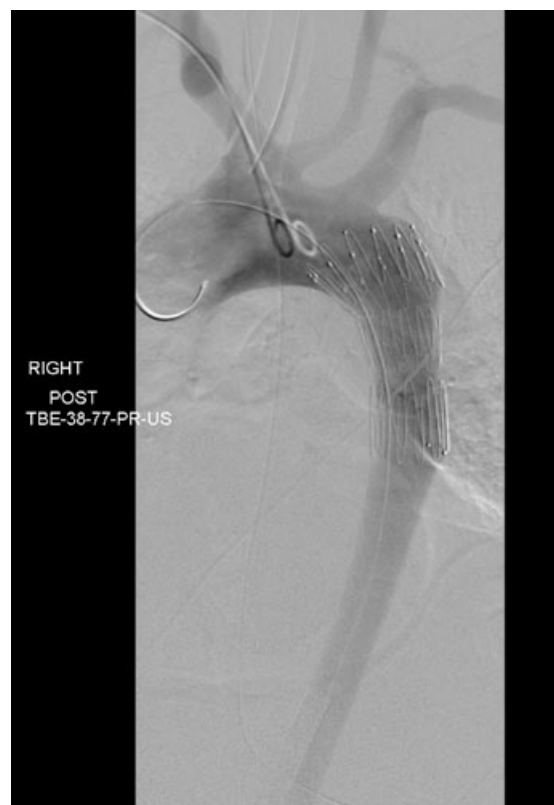

Figure 25-15 Thoracic aortic angiogram showing placement of thoracic endovascular aortic repair graft over the left subclavian artery, resulting in exclusion of antegrade flow in the entry tear proximally.

Atherosclerotic Disease: Aneurysm

Atherosclerotic, posttraumatic, and chronic dissections with dilatation and infectious aneurysms may affect the thoracic aorta. Recognizable symptoms (e.g., chest and back pain caused by enlargement of the aneurysm against the vertebral column) and discovery on routine chest x-ray are common presentations. Indications for treatment include symptomatic aneurysms, enlarging aneurysms, and aneurysms larger than 5.5 cm in diameter in the ascending or 6.5 cm in the descending thoracic aorta. Aneurysms in the ascending aorta and aortic arch are approached through a median sternotomy and usually necessitate axillary artery perfusion in order to provide selective brain perfusion while the body is under a no-flow condition known as circulatory arrest. The patient is often placed in hypothermic (18 to 22°C) total circulatory arrest to protect the brain and viscera. Numerous grafting and repair techniques are used; most include resection and grafting of the aneurysmal tissue with Dacron grafts.

An alternative approach to open surgery is TEVAR, which involves placement of an endovascular stent to exclude the aneurysmal segment of the diseased aorta. Results have been successful in a selected group of patients when the aneurysm is confined to the descending thoracic (or abdominal) aorta. Multiple studies, which include registries, randomized control and retrospective studies, have demonstrated the safety and efficacy of this technique. Cardiovascular and pulmonary complications and spinal cord ischemia occur less often in the TEVAR group when compared to the open group (Figure 25-16).

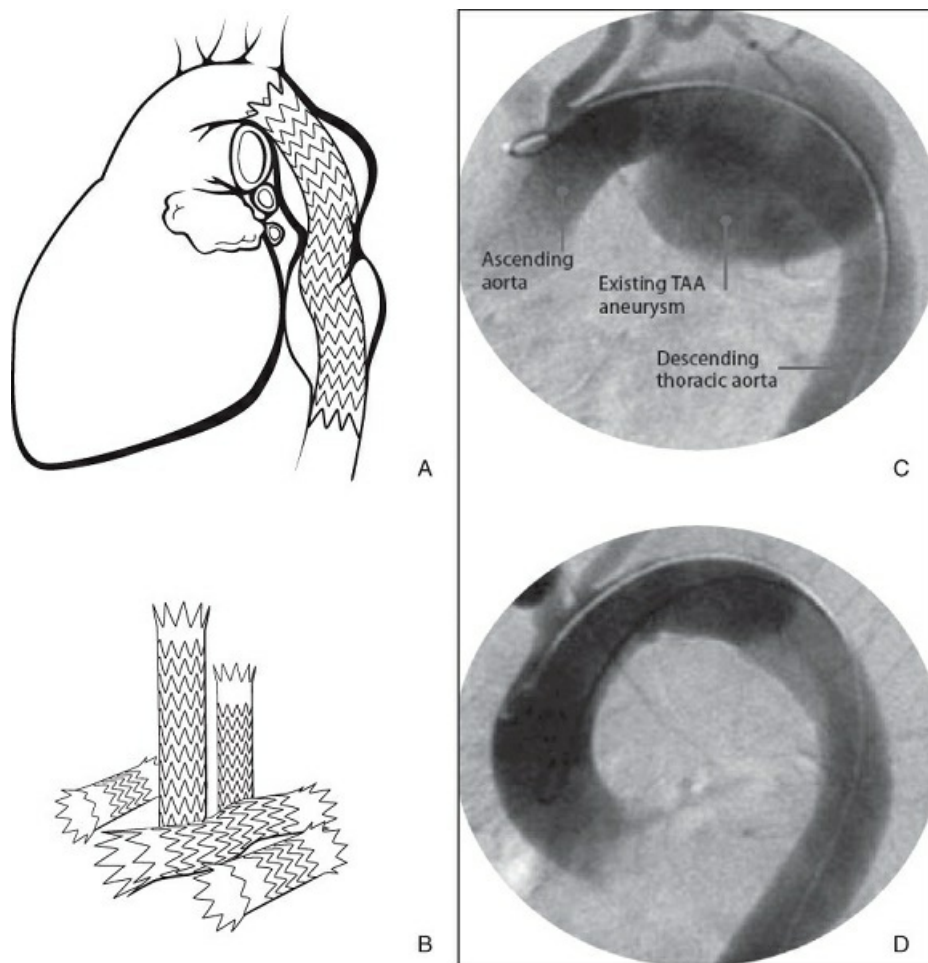

Figure 25-16 TAG endovascular graft. A, Artist's rendition of the delivery of a TAG thoracic endoprosthesis, allowing for endovascular repair of a thoracic aortic aneurysm (TAA). B, TAG thoracic endoprosthesis. C,

Preoperative TAA. D, Postoperative TAA. No blood flow to the aneurysm. All blood flows through the TAG thoracic endoprosthesis. (Adapted with permission from W.L. Gore & Associates, Inc., Medical Products Division. *An Endovascular Treatment for Thoracic Aortic Aneurysm*. Flagstaff, AZ; 2005.)

DISEASES OF THE THORACIC CAVITY: CHEST WALL, MEDIASTINUM, AND LUNGS

Thoracic surgeons treat a large number of patients with both benign and malignant disease processes (e.g., lung and esophageal cancer, pleuropulmonary infection, chest trauma). An understanding of the anatomic structures of the thoracic cavity and familiarity with respiratory physiology are crucial elements for a thorough understanding of this field.

ANATOMY

The thorax is a flexible cage whose framework is made up of the ribs, sternum, vertebrae, scapula, and clavicles. Its main function is to facilitate the mechanics of ventilation. These structures also protect the heart, lungs, and great vessels from trauma. The inner pleural cavity is lined by a layer of parietal pleura, whereas the lungs are covered by visceral pleura. These linings allow frictionless movement of the lungs with normal respiration and normal flow of lymphatics.

The trachea bifurcates into the right and left mainstem bronchi; subsequent branching results in a total of 23 generations of airways. The right lung is made of three lobes: upper, middle, and lower; the left has two lobes: upper and lower. Each lobe is further subdivided into bronchopulmonary segments. These are the anatomic units of the lung with an individual blood supply and bronchus. There are generally 10 segments on the right and 8 on the left.

The last generation of the airway is the terminal bronchiole, which ends in alveolar ducts and sacs. This is where gas exchange occurs between the sacs and the capillaries, which are the terminal destinations of the pulmonary arterial system.

PHYSIOLOGY

Inspiration is an active process caused by coordinated muscular contraction (mainly the intercostal muscles and diaphragm, and, to a lesser extent, the sternocleidomastoid and serratus posterior muscles). This process decreases the intrathoracic pressure and leads to inflow of air. At the end of inspiration, elastic recoil of the chest wall and of the lungs increases the intrathoracic pressure and forces air out. Thus, expiration is a passive process.

The alveoli are held open by a balance between the outward elastic recoil of the chest and the inward collapse of the lung. Pulmonary surfactant, which is secreted by type II pneumocytes, helps keep alveoli open by decreasing the surface tension within the alveoli.

PATHOPHYSIOLOGY

Pathology of the thoracic cavity includes anything that disrupts the normal respiratory function and includes a variety of inflammatory, infectious, and neoplastic processes. Details are discussed under specific disease

processes.

CLINICAL PRESENTATION AND EVALUATION

Thoracic pathology presents in a number of ways, from an asymptomatic abnormality detected on chest x-ray to life-threatening hemoptysis. The workup is influenced by the presentation.

History

A thorough history is part of the workup of any thoracic problem. The history emphasizes the following elements:

1. Past illnesses (episodes of pneumonia, bronchitis, asthma, or other related illness)
2. Allergies that affect the respiratory system
3. Exposure (occupational or other, including ionizing radiation, asbestosis, or other chemical exposure)
4. Habits (smoking or exposure to secondhand smoke)
5. Previous chest x-rays or their interpretation

Physical Examination

A thorough, complete physical examination is an essential part of the thoracic workup. The examination should focus on the integrity of the chest wall, auscultation and percussion of the lungs, and drainage of the lymph nodes in the axilla, neck, and scalene area.

Laboratory and Diagnostic Evaluation

Initial tests include posteroanterior and lateral chest x-rays and laboratory tests (e.g., complete blood count, blood chemistry). More specialized tests include sputum culture and sensitivity, cytology, arterial blood gases, and pulmonary function tests. Further radiologic evaluation is done most often by CT scans, positron emission tomography scans, MRI, and radionuclide studies. Direct evaluation of the airways is done with bronchoscopy.

TREATMENT

After a thorough workup that includes diagnostic tests, a tentative diagnosis can usually be made. Some pathology, especially infectious and inflammatory diseases, may be managed nonoperatively. The details of treatment of these medical diseases are beyond the scope of this chapter, but some of the basic principles are discussed later. Other types of pathology (e.g., neoplasm) are managed primarily with surgery. This treatment is more fully described.

Hemoptysis

The principal causes of hemoptysis have changed, over the last two decades, from tuberculosis and bronchiectasis to bronchitis and cancer. Bronchitis and other inflammatory and infectious processes now account for approximately 50% of cases of hemoptysis. Tumors account for almost 20%. Most hemoptysis is

treated with bed rest, humidification, antitussives, antibiotics, and sedation.

Any patient who has persistent, recurrent, or massive hemoptysis should undergo a thorough workup. If the hemoptysis is not massive (< 400 mL/24 hour), the workup can be done electively. If it is massive, the patient requires immediate diagnostic and therapeutic intervention. In approximately 90% of cases, posteroanterior and lateral chest x-rays followed by bronchoscopy show the cause of hemoptysis. Bronchoscopy is necessary to identify the site of bleeding. The patient is positioned with the side of the bleeding dependent, to minimize aspiration of blood into the other lung. Endobronchial occlusion of the appropriate bronchus is then performed. If bleeding is massive, an aortogram with bronchial arteriography facilitates management because bronchial artery embolization temporarily controls hemoptysis in some patients. Determining the site of bleeding can be difficult because blood may collect throughout the endobronchial tree. Diligent bronchoscopy with occluding catheters and angiography may be necessary.

Surgical treatment is based on the etiology of the hemoptysis. In benign disease, as little lung as possible is resected. For any potentially curable malignancy, more extensive anatomic resection is necessary. The photocoagulating yttrium-argon-garnet (YAG) laser is used with some success to control hemoptysis from proximal endobronchial tumors.

Solitary Pulmonary Nodule

Some pulmonary masses are first noted as incidental findings on chest x-ray. If the radiograph shows a solitary pulmonary nodule or coin lesion, a workup is required to formulate a management plan (Figure 25-17). The importance of previous chest radiographs cannot be overstated. Management decisions are greatly affected by knowledge of prior lesions and estimates of growth rates. Stable lesions or those that double in size in less than 6 months are usually benign. New or enlarged masses must be presumed malignant until proved benign.

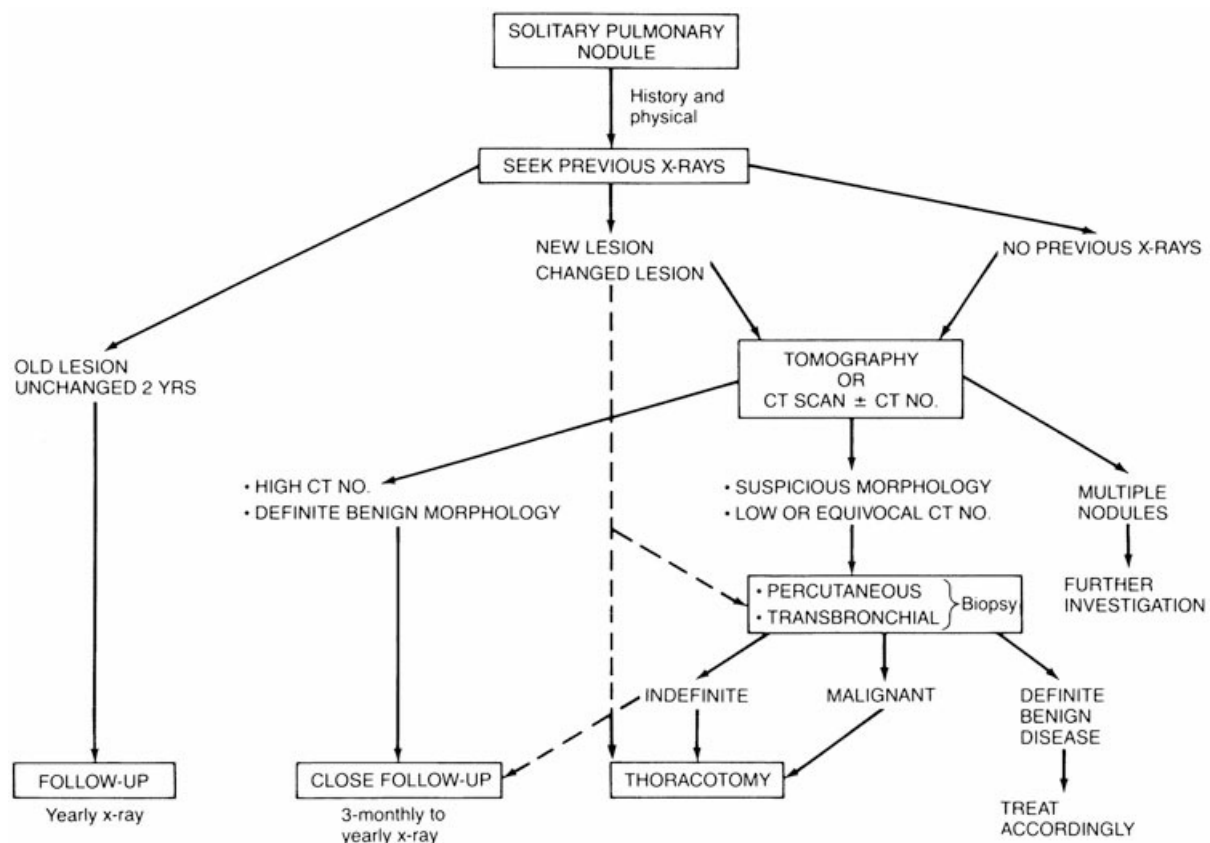

Figure 25-17 Management plan for the assessment of patients with an asymptomatic solitary pulmonary nodule. CT, computed tomography. (From Lawrence PF. *Essentials of Surgical Specialties*. 3rd ed. Philadelphia, PA: Lippincott Williams & Wilkins; 2007.)

Pleural Effusion

For diagnostic and therapeutic reasons, pleural effusions (fluid in the pleural space) are divided into two types: transudates and exudates. Transudates originate from some external cause that upsets the normal balance of fluid secretion and absorption in the pleural space, allowing fluid to accumulate. Common causes include congestive heart failure, cirrhosis, and atelectasis. Exudates are caused by primary disease processes of the pleural cavity (e.g., malignancies that exude fluid or block lymphatic channels).

Symptoms of pleural effusions include shortness of breath, pleuritic pain, and a sense of fullness in the chest. Decreased breath sounds and dullness to percussion are noted on physical examination. Thoracentesis is the primary diagnostic procedure. The fluid is analyzed to determine whether it is a transudate or an exudate (Table 25-4). Gram stain and culture are also routinely performed. Usually, removal of as much fluid as possible allows subsequent chest x-rays to detect otherwise hidden lesions.

TABLE 25-4 Tests to Differentiate Transudative from Exudative Pleural Fluid

Test	Exudate	Transudate
Protein (g/dL)	> 0.3	< 0.3
Pleural fluid/serum protein (g/dL)	> 0.5	< 0.5

Lactate dehydrogenase (IU/L)	> 200	< 200
Pleural fluid/serum lactate dehydrogenase (g/dL)	> 0.6	< 0.5

Treatment of a pleural effusion depends on its cause (Table 25-5). Transudates rarely require chest tube drainage. They are treated by addressing the underlying cause (e.g., congestive heart failure). Exudates usually require chest tube drainage. Malignant effusions often recur after thoracentesis alone. They also require chest tube drainage. Drainage of the pleural space with a chest tube until the space is dry and instillation of a chemical sclerosing agent (e.g., tetracycline, bleomycin, talc) prevents reaccumulation in 60% to 80% of cases. For sclerosis to be effective, the underlying lung must re-expand and allow apposition of the visceral and parietal pleura. Occasionally, mechanical abrasion (pleurodesis) or excision of the pleura (pleurectomy) is indicated.

TABLE 25-5 Common Causes of Pleural Effusion

Transudates	Exudates
Congestive heart failure	Infection
Cirrhosis	Malignancy
Hypoalbuminemia	Chylothorax
Nephrotic syndrome	Tuberculosis

Lung Abscess

A lung abscess is suspected in any patient who has a fever and an air–fluid level seen within the lung parenchyma on chest x-ray. CT scan usually permits differentiation between a lung abscess (parenchymal process) and an empyema (extraparenchymal process). The most common cause of lung abscess is aspiration pneumonia. Persistent pneumonia can evolve into a lung abscess, as can pulmonary infarction. A bronchial neoplasm or an aspirated foreign body may also be the cause and can be excluded by bronchoscopy.

Treatment of a lung abscess consists of prolonged antibiotic therapy and vigorous respiratory physiotherapy. Until the pathogen is identified, broad-spectrum antibiotics are indicated. An abscess caused by aspiration may include *Staphylococcus* species, fusiform bacilli, α -hemolytic streptococcus, and *Bacteroides fragilis*. Patients who are immunocompromised because of acquired immune deficiency syndrome (AIDS), chemotherapy, or malignancy may harbor Gram-negative organisms, such as *Proteus*, *Pseudomonas*, *Escherichia coli*, and *Klebsiella*.

In most patients with a lung abscess, bronchoscopy is indicated to obtain cultures, promote drainage, and rule out an endobronchial tumor or foreign body. Surgery is indicated only if the patient continues to be septic, has an enlarging cavity, or has a resectable endobronchial lesion. Resection and tube drainage of the abscess are the principal surgical treatment techniques.

Pneumothorax

Pneumothorax is partial or total collapse of the lung caused by air collecting in the pleural space. It eliminates

the normal negative intrapleural pressure that counteracts the elastic recoil of the lung and prevents lung collapse. Spontaneous pneumothorax may be caused by rupture of subpleural blebs. Sometimes, it occurs for no apparent reason (primary) or is caused by lung pathology (secondary). The diagnosis is made by history (chest pain or pressure) and physical examination (decreased breath sounds on auscultation and tympany on percussion). The diagnosis is confirmed by chest x-ray. Care is taken to differentiate a pneumothorax from hyperinflated bullae, which also appear with no lung markings (e.g., giant bulla) on chest x-ray.

A significant or symptomatic pneumothorax usually requires a chest tube. The tube is placed in the fourth or fifth interspace in the midaxillary line, unless the pneumothorax is loculated. In this case, the tube may be more appropriately directed using ultrasound or CT guidance. The tube should reach the apex of the thoracic cavity, where most blebs are located. After anesthetizing the area, a 2- to 4-cm incision is made, and blunt dissection with a surgical clamp (Peon) through the muscles, over the top of the rib, and into the pleural cavity allows easy placement of the tube. For spontaneous pneumothorax, a 28-French tube is adequate. The tube is placed to -20 cm H₂O suction. A lung that reinflates too rapidly may cause significant transient pain that requires analgesia. The chest tube usually can be removed after the air leak stops. Occasionally, patients who have prolonged air leaks are discharged with chest tubes in place, connected to a one-way valve.

Surgical intervention should be considered for patients who have an air leak that persists for more than 7 to 10 days, recurrent pneumothorax, or bilateral simultaneous pneumothoraces. Surgery is considered for an initial pneumothorax in certain patients whose occupations put them at risk, such as deep-sea divers or airline pilots. Surgery consists of closure and exclusion of the ruptured bleb or any other large blebs with surgical staplers and mechanical pleurodesis. Pleurodesis, the creation of a fibrous adhesion between the visceral and the parietal layers of the pleura, is accomplished by abrading the parietal pleura with dry gauze to create an inflammatory reaction. This reaction, when coupled with complete lung expansion, ensures obliteration of the pleural space and prevents recurrence of pneumothorax. Mechanical pleurodesis is preferred over pleurectomy (removal of the pleura) because it has a much lower complication rate. A newer surgical approach is video-assisted thoracoscopic surgery (VATS). VATS allows resection of blebs, lysis of adhesions, and sclerosis through multiple, small (about 1 cm) incisions on the chest. The thoracoscopic approach permits earlier mobilization, discharge, and return to normal activity.

Empyema

Empyema is an abscess of the pleural space and typically occurs in conjunction with an underlying bronchopulmonary infection such as pneumonia. Initially thin, the fluid changes to a thick fibrin-laden collection after a few days and must be drained with a large chest tube. Indications for drainage include organisms seen on Gram stain, pH less than 7.1, glucose less than 40 mg/dL, and lactate dehydrogenase greater than 1000 IU/L (Light's criteria), all of which are indicative of a cellular exudate. The chest tube can be removed once the space is evacuated, the lung has re-expanded, and the fluid is no longer purulent. The tube may be left in place for several weeks and may be allowed to extrude over several more weeks. If treatment is delayed, tube drainage will not suffice because the thick fluid in later stages of empyema will not be completely evacuated with a chest tube alone. In these cases, more invasive methods may be needed. In a procedure called decortication, VATS can be used to drain loculations and remove the encasing fibrin peel. Complex empyemas may require further procedures (e.g., additional chest tubes, rib resection and drainage,

decortication) (Figure 25-18). Obliteration of the pleural space is the single most important principle that guides therapy for empyema. Once adherence between the parietal and the visceral pleural surfaces occurs, resolution is all but ensured. If the lung cannot expand adequately to fill the space, the space must be obliterated by other means. One method includes transposing thoracic muscles into the pleural cavity (commonly used muscles are the serratus anterior or latissimus dorsi). Another old method used for tuberculosis is to collapse the chest wall by excising ribs (called a *thoracoplasty*). This latter option is quite disfiguring and is rarely used in modern surgery.

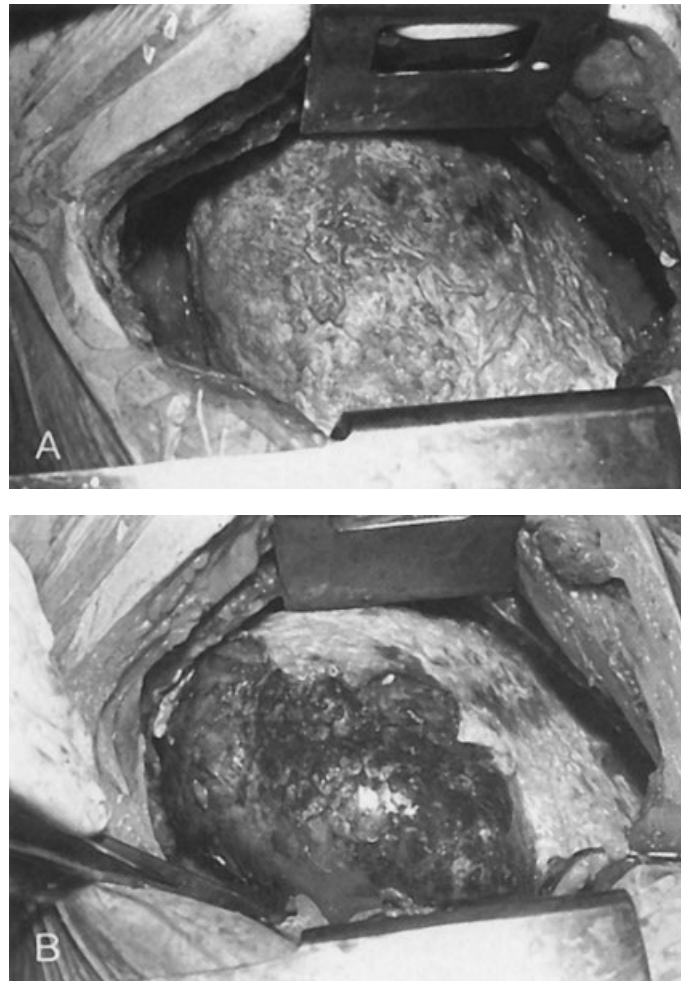

Figure 25-18 A, Lung trapped by exudative rind. Note the space between the lung and the chest wall. B, Partial decortication. The lung is released from entrapment and is beginning to expand. (From Lawrence PF. *Essentials of Surgical Specialties*. 3rd ed. Philadelphia, PA: Lippincott Williams & Wilkins; 2007.)

Trauma

Although chest trauma accounts for 25% of all trauma deaths, fewer than 15% of patients who have chest trauma require thoracic surgery. It is important for all physicians to understand thoracic trauma. Chest trauma causes a wide variety of conditions, the most common of which are discussed here.

Open Pneumothorax

In open pneumothorax, the integrity of the chest wall is disrupted by an opening into the thorax. This

opening interferes with respiration because it disrupts the negative pressure that is normally present for lung expansion. It is corrected with an occlusive dressing over the hole and a chest tube or, conversely, by endotracheal intubation with positive pressure breathing, which obviates the need for an intact chest wall. Definitive treatment requires operative debridement and wound closure, often with muscle flaps.

Tension Pneumothorax

A tension pneumothorax develops when a pneumothorax causes pressure to build within the thorax, as with a one-way valve effect. A tension pneumothorax is often an emergency, with acute, severe shortness of breath. Decompression with a chest tube or a large-bore needle (inserted over the second or third rib in the midclavicular line) is followed by a confirmatory chest x-ray. The tension is the result of positive pressure in the chest, which causes the lung to deflate and mediastinal structures to shift. This shifting of structures can kink the superior and inferior vena cavae, leading to a relative obstruction of venous return to the heart. Symptoms include shortness of breath and light-headedness. Signs include absent breath sounds, hypotension, and often jugular venous distension. Cardiovascular collapse may occur. Placement of a chest tube rapidly alleviates this condition.

Massive Hemothorax

Significant bleeding into the thoracic cavity can interfere with respirations by limiting the volume available for lung expansion. Most cases are treated with chest tube drainage. Operation is indicated for a continued blood drainage rate of greater than 200 mL/hour for 4 hours or more or an initial drainage of greater than 1.5 L.

Flail Chest

Fracture of a rib or ribs in more than one location may cause a portion of the chest wall to move paradoxically to the rest of the chest. On inspiration, as the rest of the chest expands, this segment is pulled in by the intrathoracic negative pressure. On expiration, as the normal chest wall collapses inward, this segment bulges outward because of the positive intrathoracic pressure. If physiologically severe compromise is demonstrated, the patient may require mechanical ventilation until the chest wall is stabilized by surgery or fracture healing. The most significant pathology is usually not the flail segment of chest wall, but damage to the underlying lung.

Neoplasms

Chest Wall Tumors

Half of all chest wall tumors are primary tumors. Of these, 60% are malignant. The rest are metastatic, arising mainly from lung, thyroid, GI, or genitourinary tumors. Both types usually cause enlarging chest wall masses. Malignant lesions are more often painful, perhaps because of rapid expansion. The most common primary malignant tumor is chondrosarcoma. The most common benign tumor is fibrous dysplasia (Table 25-6).

TABLE 25-6 Chest Wall Tumors

Benign	Malignant
Fibrous dysplasia	Chondrosarcoma

Chondroma	Osteogenic sarcoma
Osteochondroma	Plasmacytoma
Eosinophilic granuloma	Ewing's sarcoma

All chest wall tumors should be considered malignant until they are proven benign. A careful history and physical examination may show a source of metastatic disease. Posteroanterior and lateral chest x-rays and CT scan of the chest are performed to further define the tumor. CT scan details whether the mass is solitary and provides an assessment of the underlying lung parenchyma and mediastinal structures. A bone scan helps to determine other sites of osseous involvement.

With the exception of plasmacytoma, which is treated as systemic myeloma, most solitary primary malignant tumors are removed with a wide excision that encompasses involved soft tissues, ribs, sternum, and underlying lung or pericardium. Margins of 2 to 4 cm are recommended, and a variety of muscle pedicle flaps are used for reconstruction. Patients who have Ewing's sarcoma, osteogenic sarcoma, or other soft-tissue sarcomas are candidates for postoperative adjuvant therapy with radiation therapy, chemotherapy, or both.

Mediastinal Tumors

A number of benign and malignant tumors, both primary and metastatic, occur in the mediastinum. Although most tumors are first found on standard posteroanterior or lateral chest x-rays, CT scanning is essential to localize the tumor accurately. MRI offers no significant advantages over CT scanning, except in posterior paraspinal tumors.

Mediastinal tumors are divided according to their location (Figure 25-19). The anterior mediastinum is defined by an imaginary line that extends along the anterior wall of the trachea and down over the anterior pericardium. The posterior mediastinum is defined by an imaginary line that extends from the anterior border of the vertebral bodies to the costovertebral sulci. The middle mediastinum is the space in between. Tumors occur most often in the anterior mediastinum and least often in the middle mediastinum.

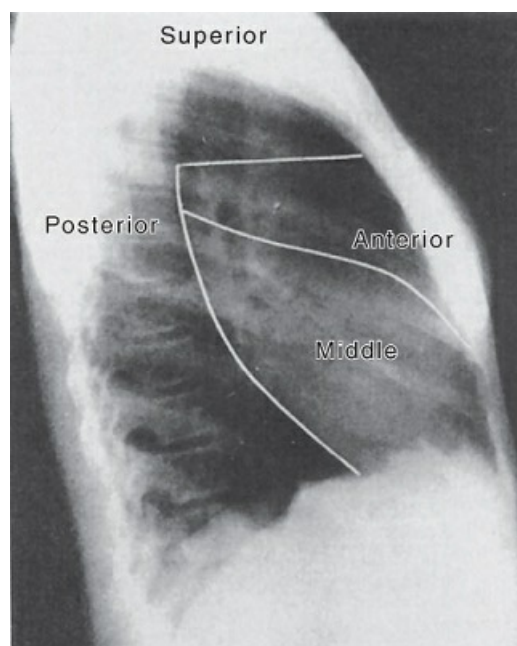

Figure 25-19 Lateral film of the chest showing the anatomic divisions into four subdivisions of the mediastinum. (Reprinted with permission from Sabiston DC, Spencer FC, eds. *Surgery of the Chest*. Philadelphia, PA: WB Saunders; 1990:872.)

The most common tumors of the anterior mediastinum are thymoma, substernal thyroid tumor, teratoma (germ cell tumor), and lymphoma. Symptoms in patients with malignant lesions include chest pain, dyspnea, fever, chills, and cough. Patients who have benign lesions are usually asymptomatic, and the lesions are found only on routine chest x-ray. A careful history and physical examination can give clues as to the type of tumor present.

Lymphoma can cause night sweats, weight loss, and peripheral adenopathy. Lymphomas are best treated with chemotherapy and radiation. A mediastinal germ cell metastasis can appear as a testicular mass. A thymoma can cause symptoms of myasthenia gravis. A substernal thyroid tumor often partially compresses the trachea, one of the few tumors to do so. Excision is the best treatment, except for lymphoma, which usually requires anterior mediastinotomy and biopsy to make the diagnosis if no extramediastinal adenopathy exists. Almost all substernal thyroids can be removed through a cervical incision. Resection of all other anterior mediastinal tumors is best approached with a median sternotomy.

The most common masses in the middle mediastinum are enterogenous cysts and metastatic lymph nodes from lung cancer. Asymptomatic mediastinal adenopathy can be a manifestation of sarcoidosis and can be diagnosed by mediastinoscopy. Middle mediastinal cysts (bronchogenic, esophageal, and pleuropericardial) are removed by lateral thoracotomy to rule out a malignancy that has similar radiographic findings.

The most common tumors of the paravertebral sulci are of neurogenic origin: neurilemoma, neurofibroma, ganglioneuroma, and neuroblastoma. Tumors in this location must be evaluated by MRI to determine whether there is extension into the spinal canal. If they extend into the canal, a combined neurosurgical–thoracosurgical approach is essential to ensure complete removal. Failure to remove the spinal canal component can cause paralysis years later, as the residual tumor slowly grows and presses against the spinal cord.

Lung Cancers

Lung cancer is the most common nondermatologic cancer in North America. It accounts for 14% of all new cancers and 30% of cancer deaths and is now the leading cause of cancer death in both men and women. More than 85% of patients with lung cancer have a significant smoking history. Other reported causative exposures are to radioactive materials, including asbestos dust and fluorspar, and secondary cigarette smoke.

The pathology of lung cancer may be either primary or secondary. Primary lung cancer progresses from dysplastic changes to in situ changes to frankly invasive carcinoma. It develops from two distinct cell lines, large cell lines (e.g., squamous cell, adenocarcinoma, mixed cell type) and small cell lines (e.g., oat cell, intermediate cell type, mixed cell type). Information about cell type is obtained from a variety of diagnostic procedures. These include cytologic evaluation of sputum and bronchial washings, and histologic and cytologic evaluation of tumor tissue obtained by direct or transpulmonary biopsy. The biopsy is performed through the bronchus or the chest wall by fine-needle aspiration. Identification of the originating cell line is important in determining treatment. Because tumors from the small cell line tend to metastasize earlier, they are often managed systemically with a combination of chemotherapy and radiation therapy rather than with a

primary surgical approach. However, surgery may play a role in selected early lesions that have no evidence of metastasis. Patients with neoplasms of large cell origin are always evaluated with resection in mind because surgical removal offers the best chance for cure.

Secondary lung cancers are caused by metastasis of lesions elsewhere in the body. These lesions usually originate in the breast, GI system, genitourinary tract, or soft tissue. Surgery is an option when there is no evidence of other distant metastatic lesions. In some cases, surgical removal of solitary or well-localized metastatic lesions in the lung is justified by improvement in the survival rate. The development of metastatic lesions to the lung carries a generally poor prognosis. However, aggressive combination therapy can produce long, disease-free intervals and, in some cases, improve survival rate.

The clinical presentation of lung cancer is highly variable. Approximately 5% of patients are asymptomatic, and a lesion is discovered incidentally by chest x-rays performed for some other reason. Because the yield is low, especially in nonsmokers, routine screening chest x-rays are usually not recommended, although screening of selected populations may be revisited. If radiographs show a solitary pulmonary nodule (coin lesion), a workup is required to formulate a management plan (see Figure 25-17). Stable lesions are usually benign. New masses and those that show enlargement are presumed malignant until proven benign.

The other 95% of patients are symptomatic, with signs and symptoms that can be categorized as bronchopulmonary, extrapulmonary, metastatic, nonspecific, or nonmetastatic (Table 25-7). Extrapulmonary signs and symptoms suggest advanced disease. Paratracheal lymph node metastases may produce hoarseness because of involvement of the recurrent laryngeal nerve. Superior vena cava obstruction may occur with right-sided nodal enlargement or direct invasion. Pleural effusion may be caused by metastatic disease in the pleura, obstructive pneumonia, or lymphatic obstruction. Neurologic changes, abnormal liver function test results, and bone pain suggest metastases. A thorough search for metastases must be undertaken with CT scans of the brain and abdomen and bone scans. Nonmetastatic symptoms (paraneoplastic syndromes) occur in a small percentage of patients and may be very early signs of primary lung cancer. These include hypercalcemia and inappropriate secretion of antidiuretic hormone.

TABLE 25-7 Signs and Symptoms in Patients with Lung Cancer

Type	Signs and Symptoms
Bronchopulmonary	Cough (most common symptom) Chest pain (may indicate involvement of chest wall) Dyspnea (because of airway obstruction or pleural effusion) Hemoptysis
Extrapulmonary	Superior vena caval obstruction Hoarseness (recurrent laryngeal nerve invasion) Pleural effusion
Metastatic	Neurologic (headache, change in mental status) Skeletal (bone pain) Visceral (liver or adrenal metastases are often asymptomatic)
Nonspecific (usually occur late in the course of the disease)	Weight loss Anemia

Fatigue	
Nonmetastatic	Dermatologic (hyperpigmentation, dermatomyositis)
Endocrine (some tumors secrete hormone-like substances causing hypercalcemia or syndrome of inappropriate antidiuretic hormone secretion)	Vascular (lung cancer patients may become hypercoagulable) Neurogenic (Eaton–Lambert syndrome, autonomic neuropathy, etc.) Metabolic (hypercalcemia, Cushing syndrome, carcinoid syndrome, etc.) Hematologic (anemia, thrombocytosis, etc.) Skeletal (pulmonary osteoarthropathy, clubbing)

Once the possibility of bronchogenic cancer is raised, the physician must formulate a management plan. The plan depends on a precise diagnosis, the stage of the disease, and the ability of the patient to undergo operative treatment. The following three questions must be answered:

1. What is the diagnosis?
2. Can the patient undergo an operation?
3. Can the patient tolerate the maximally anticipated lung resection?

Diagnosis

The diagnosis of bronchogenic carcinoma is confirmed by bronchoscopy or percutaneous needle biopsy. Flexible or rigid bronchoscopy is used to visualize proximal tumors. Direct biopsy (or the use of washings and brushings) provides a precise diagnosis in more than 90% of patients. Even patients with peripheral lesions that are not directly visible endoscopically can undergo biopsy with fluoroscopic guidance into the appropriate bronchopulmonary segment. Lesions that are not amenable to bronchoscopic biopsy are evaluated with percutaneous needle biopsy guided by either fluoroscopy or CT scan. Cytologic analysis is also performed, although some needles yield only a small histologic specimen. In most cases, clinical management is properly guided by the findings of needle biopsy.

The stage of the tumor determines the treatment. The size and spread of the tumor are important elements of staging. The most widely used classification is the TNM system of the American Joint Committee on Cancer Staging:

- **T** = Size and location of the tumor
- **N** = Presence and location of lymph node metastases
- **M** = Presence of distant metastases

The TNM classification allows the surgeon to provide a stage grouping for the patient. Based on the stage, statistical prognostication can be made for most patients. Generally, tumors with extensive contralateral lymph node involvement or metastatic disease require systemic chemotherapy and local radiation, whereas limited tumors of lower stage can be treated with surgical excision and lymph node dissection.

After the tumor is localized by bronchoscopy and radiologic evaluation, its resectability is determined. With rare exceptions, tumors at or near the carina are not considered resectable. The proximity of the tumor to vital structures can be determined with bronchoscopy and CT scanning with contrast.

In a patient who has lung cancer, the search for metastatic disease must be as complete as possible before pulmonary resection is performed. Pulmonary resection that leaves malignancy behind is both fruitless and

dangerous. Suspected lymph node involvement should be confirmed by biopsy, not x-ray. Biopsy of the hilar and paratracheal lymph nodes is performed at mediastinoscopy. Specimens also undergo microscopic and histochemical evaluation. The presence of metastases in these nodes reduces the surgical cure rate to a level at which few centers attempt surgical resection. With rare exceptions, patients with a tumor limited to the ipsilateral hemithorax, with no evidence of mediastinal lymph node metastases and no involvement of other vital structures, are considered surgical candidates (Figure 25-20).

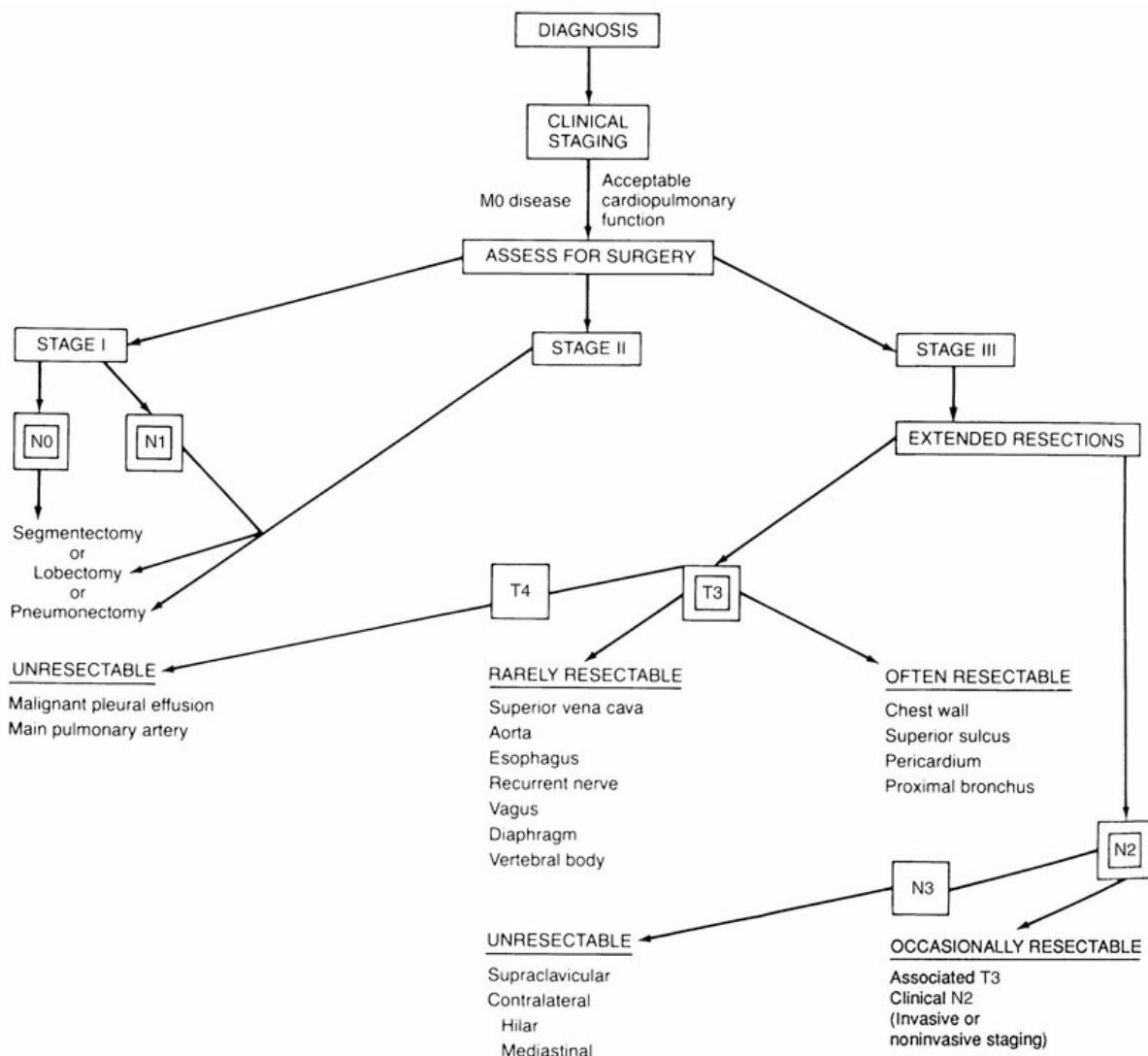

Figure 25-20 Staging of lung cancer to assess resectability. (From Lawrence PF. *Essentials of Surgical Specialties*. 3rd ed. Philadelphia, PA: Lippincott Williams & Wilkins; 2007.)

Preoperative Evaluation

The decision to perform elective thoracotomy with resection is based on the patient's ability to tolerate a thoracic operation. This judgment is based on an assessment of comorbid conditions (e.g., age; cardiac, renal, hepatic, or neurologic conditions that may adversely affect operative risk). Cardiac reserve is evaluated by history, physical examination, ECG, and, occasionally, stress testing (Figure 25-21). Pulmonary reserve is estimated by history, physical examination, and exercise testing. Evaluation is best done with pulmonary

function tests, measurement of arterial blood gases, and sometimes selective ventilation–perfusion scanning. Spirometry evaluates a number of components of respiration. It is used to measure the volume of gas expired within a specific period (forced expiratory volume; FEV) and the volume expired in the first second (FEV₁). The FEV₁ helps to identify patients who cannot tolerate pulmonary resection. An FEV₁ greater than 800 to 1000 mL is needed to avoid chronic respiratory insufficiency after surgery. Maximal voluntary ventilation is another value that is used to assess a patient's ability to tolerate thoracic surgery. Diffusion of carbon monoxide helps to evaluate the alveolar–capillary membrane and its function. Preoperative assessment of respiratory risk is outlined in Figure 25-22.

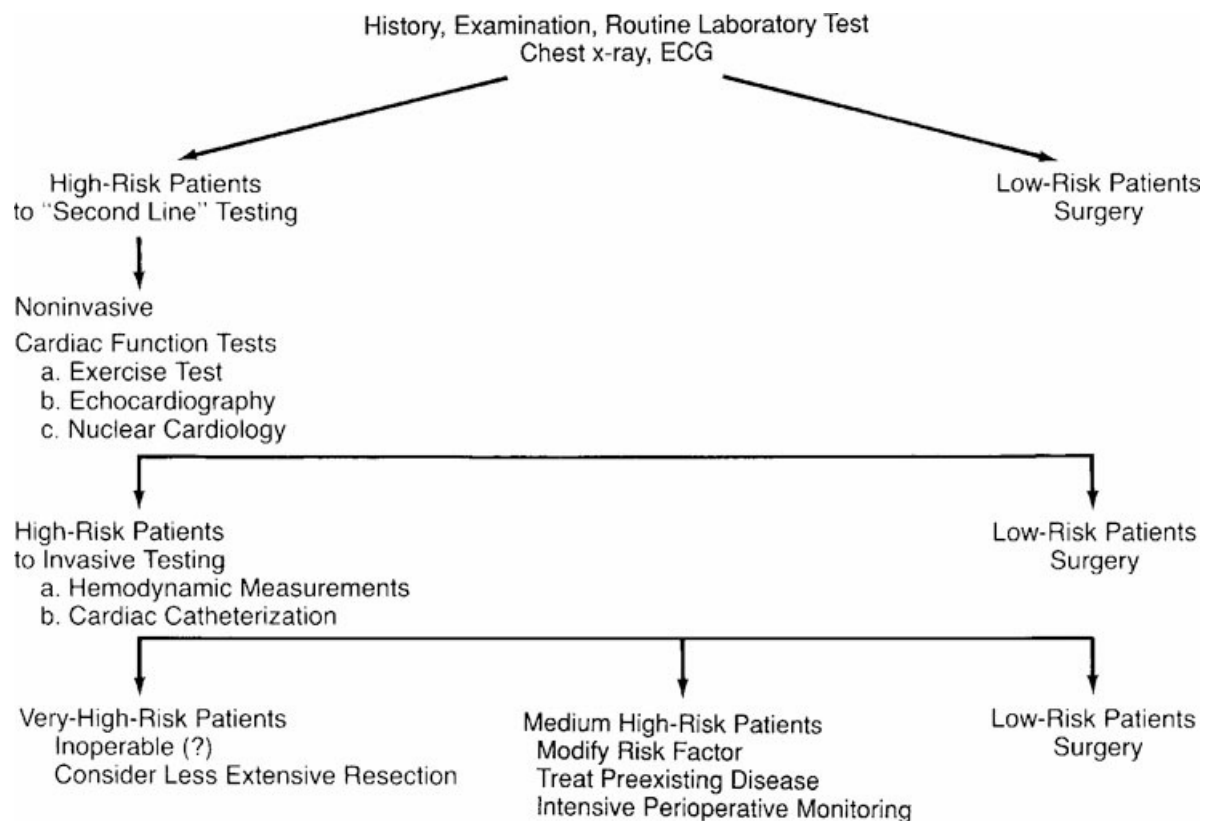

Figure 25-21 Preoperative assessment of cardiac risk. ECG, electrocardiogram. (From Lawrence PF. *Essentials of Surgical Specialties*. 3rd ed. Philadelphia, PA: Lippincott Williams & Wilkins; 2007.)

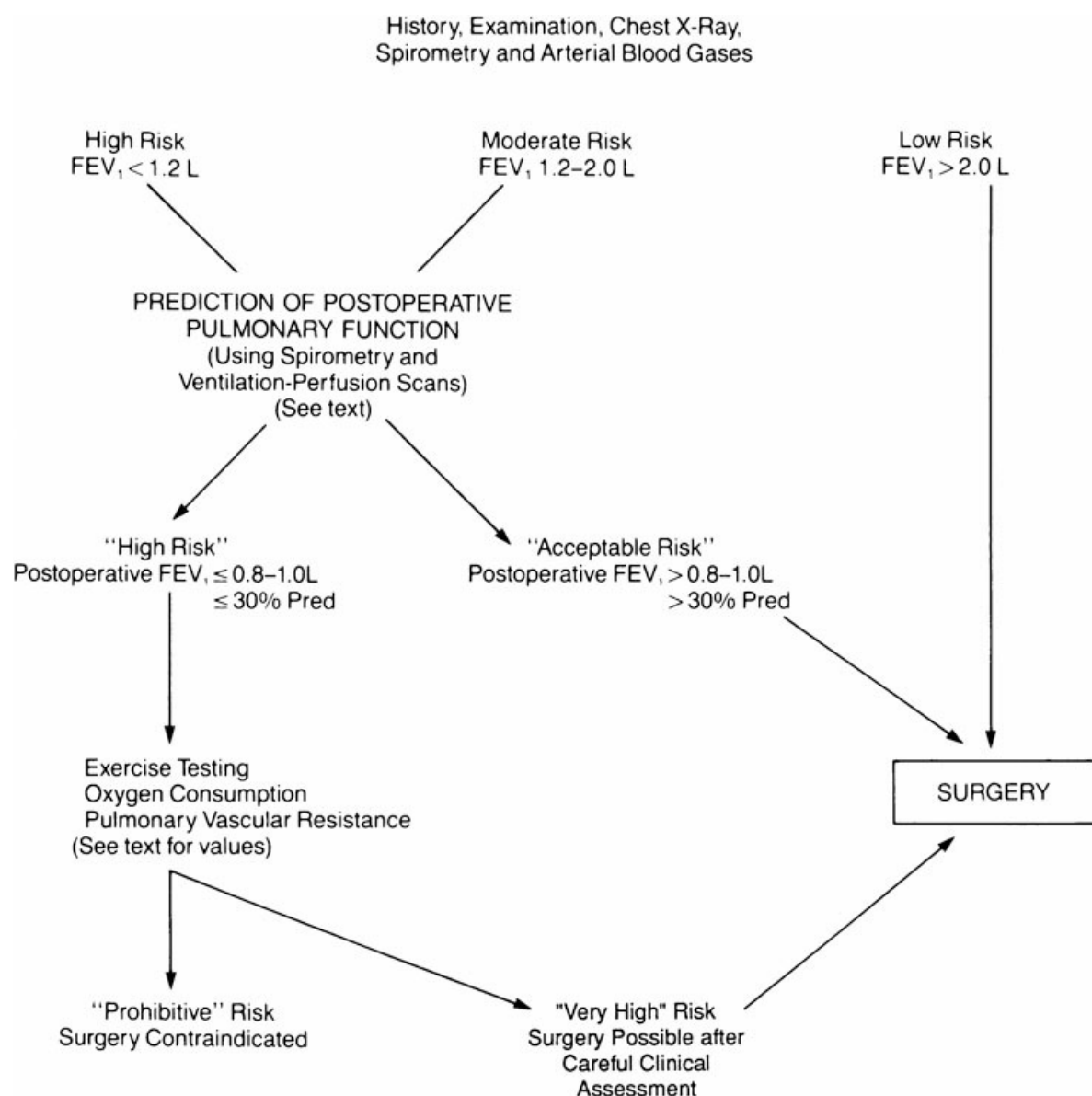

Figure 25-22 Preoperative assessment of respiratory risk. FEV₁, forced expiratory volume in 1 second. (From Lawrence PF. *Essentials of Surgical Specialties*. 3rd ed. Philadelphia, PA: Lippincott Williams & Wilkins; 2007.)

Measurement of arterial blood gases is also useful in predicting pulmonary reserve. The concentration of carbon dioxide in the blood (PCO₂) indicates the adequacy of alveolar ventilation. Carbon dioxide retention, particularly after exercise, may preclude pulmonary resection. Usually, a PCO₂ greater than 50 mm Hg contraindicates resection. Interpretation of the oxygen concentration in the blood (PO₂) is more difficult. Many believe that a PO₂ of less than 50 mm Hg, or less than 90% saturation, is usually associated with such severe dysfunction that pulmonary resection is not advisable.

Aggressive perioperative management of patients who undergo thoracotomy plays a crucial role in their recovery. In addition to careful patient selection, as outlined earlier, this management involves pulmonary physiotherapy and pain control. Factors that seem to favorably influence perioperative outcome are smoking cessation, bronchodilators, pulmonary physiotherapy, and short-term corticosteroids in patients with asthma

or bronchitis. Epidural anesthesia seems to greatly facilitate pain management and postoperative respiratory function in thoracotomy patients. It is now used routinely.

Treatment

Surgical treatment is indicated after a patient is deemed operable and the tumor is deemed resectable. Usually, stage I and some stage II tumors can be resected completely. Extensive resection can be accomplished by ligating the pulmonary vessels within the pulmonary cavity to avoid hilar involvement with the tumor and by excising segments of the chest wall, provided complete tumor removal is anticipated. The goal of anatomic resection is to completely remove the tumor yet leave enough lung tissue to permit satisfactory respiration. Lung resection may involve a segment (segmentectomy), a lobe (lobectomy), or the whole lung (pneumonectomy). A more proximal lesion requires lobectomy or pneumonectomy for complete removal. More complex operations became possible with the advent of bronchoplastic procedures and reconstruction of the tracheobronchial tree.

Resection is the best treatment for patients who have localized non-small cell primary lung cancer. The risk of death at resection is 2% to 5%, depending on the extent of the resection and the age and underlying condition of the patient (Table 25-8). The long-term survival of patients who undergo pulmonary resection depends on the stage of the tumor and its cell type. In patients who have a well-differentiated squamous cell carcinoma that is completely resected, the 5-year survival rate is 60% to 70%. Patients who have more advanced or less well-differentiated tumors carry different prognoses (Table 25-9). A small number of patients have totally resectable small cell lung cancer. Accepted primary treatment for most patients with small cell carcinoma is a combination of chemotherapy and local radiation.

TABLE 25-8 Postoperative Mortality Rate after 2,220 Pulmonary Resections for Lung Cancer

Type of Resection and Age of Patient	Number of Resections	30-Day Mortality Rate
All resections	2,220	3.7
Pneumonectomy	569	6.2
Lobectomy	1,508	2.9
Segmentectomy or wedge resection	143	1.4
60 y	847	1.3
60–69 y	920	4.1
70 y	443	7.2

TABLE 25-9 Analysis of Survival According to State and Histology from the Lung Cancer Study Group

Stage	Subset	Cell Type	4-Year Survival Stage Subset (%)
I	T ₁ N ₀	Squamous Cell	85
		Adenocarcinoma	72

T ₁ N ₁	Squamous Cell	80
	Adenocarcinoma	63
T ₂ N ₀	Squamous cell	65
	Adenocarcinoma	60
II, III	Squamous cell	37
	Adenocarcinoma	25

Postoperative mortality is excluded.

Common Complications after Pulmonary Resection

Postoperatively, early mobilization and full expansion of the lungs appear to favorably influence recovery. Patients require a variety of types of perioperative analgesia. Modalities that appear to help include local intercostal blocks, epidural analgesia, and systemic opioids, especially patient-controlled analgesia. Postoperative bleeding, pneumonia, wound infection, and cardiac events are rarely seen. The most common complication after lung surgery is atelectasis. Adequate analgesia and incentive spirometry can be helpful in its prevention. About 30% of patients may develop atrial fibrillation in the postoperative period.

Newer Surgical Procedures and Techniques

Lung Reduction Surgery

Lung reduction surgery is an innovative procedure that involves excision of a bullous portion of the lung in patients with severe emphysema. After this procedure, it is anticipated that the remaining, more normal lung will expand and that lung mechanics, including chest wall compliance, will improve, thereby palliating the severe symptoms of dyspnea. Some reported results are quite promising, but the exact indications and long-term results are still under investigation. For selected patients, lung reduction surgery is considered an alternative to lung transplantation.

Thoracoscopic Surgery

With the increasing use of minimally invasive surgery, there has been renewed interest in thoracoscopic surgery. This technique was first described in 1910. Endoscopic surgery is performed through transthoracic ports as a video-assisted procedure. There is markedly decreased postoperative pain and interference with respiratory mechanics. Often referred to as VATS, the basic technique consists of creating several small openings in the chest and using video imaging and specialized instruments similar to those used in laparoscopy to perform the necessary diagnostic or therapeutic maneuvers (Figure 25-23).

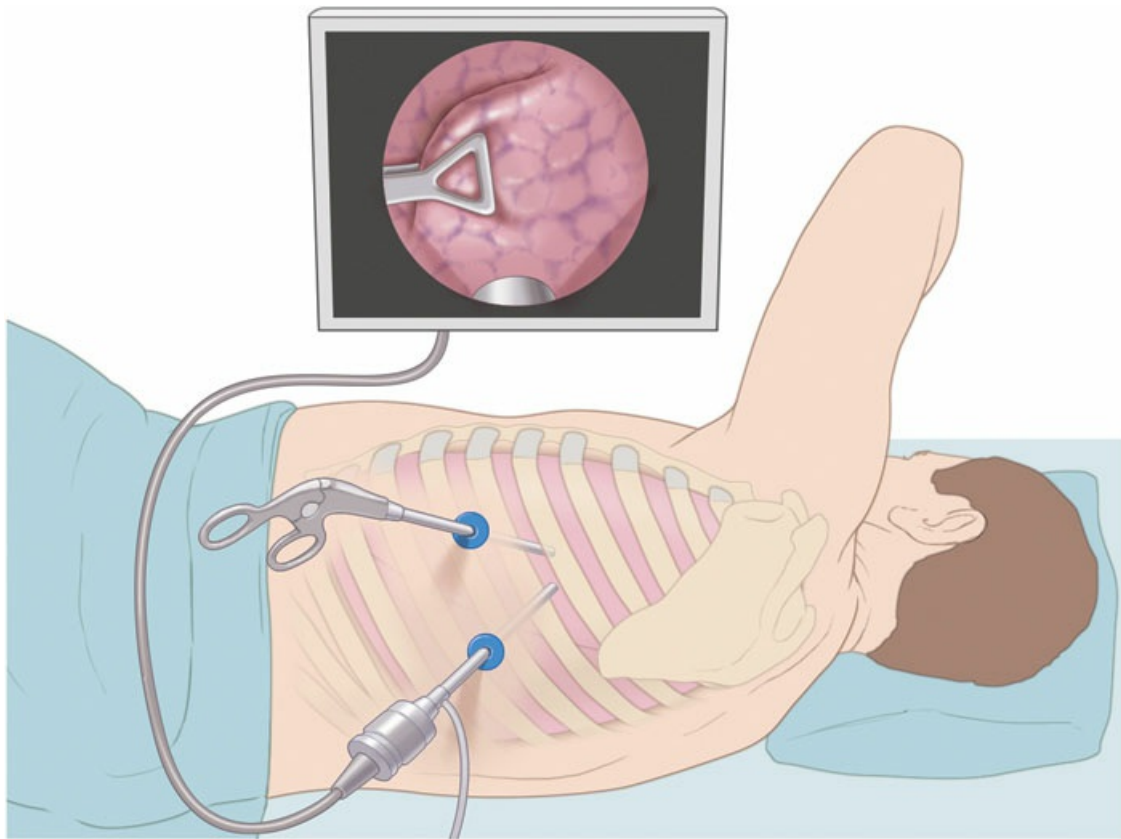

Figure 25-23 Video-assisted thoracic (thorascopic) biopsy of the lung.

This approach offers the advantage of minimal invasiveness. The small openings that are needed cause little disruption in the mechanics of respiration, and pain control is much easier than with other techniques. VATS also permits accurate diagnosis by directed biopsy. However, the size of the lesion and the presence of adhesions may limit the usefulness of this procedure. Patients who have VATS must undergo preparation for open thoracotomy, which is necessary if bleeding occurs or if the surgeon cannot accomplish the surgical objectives.

Thoracoscopy and diagnostic or therapeutic procedures are being performed in the following areas:

1. Pleural diseases: Video-assisted debridement and decortication, pleurodesis, and pleural biopsy.
2. Parenchymal diseases: Lung biopsy, management of spontaneous pneumothorax, and management of bullous disease.
3. Pulmonary nodules: Investigation of the indeterminate solitary pulmonary nodule (if it is accessible).
Definitive treatment for lung cancer is also being done by VATS lobectomies.
4. Mediastinal procedures: Investigation of primary lesions of the mediastinum (thymectomy, biopsy of mediastinal masses, excision of bronchogenic or esophageal cysts).
5. Thoracic sympathectomy for hyperhidrosis.

SUGGESTED READINGS

Fattori R, Cao P, Rango P, et al. Interdisciplinary expert consensus document on management of type B aortic dissection. *J Am Coll Cardiol.* 2013;61(16):1661–1678.

- Fox N, Schwartz D, Salazar JH, et al. Evaluation and management of blunt traumatic aortic injury: a practice management guideline from the Eastern Association for the Surgery of Trauma. *J Trauma Acute Care Surg.* 2015;78(1):136–146.
- Head SJ, Davierwala PM, Serruys PW, et al. Coronary artery bypass grafting vs. percutaneous coronary intervention for patients with three-vessel disease: final five-year follow-up of the SYNTAX trial. *Eur Heart J.* 2014;35(40): 2821–2830.
- Leon MB, Smith CR, Mack MJ, et al. Transcatheter or surgical aortic-valve replacement in intermediate-risk patients. *N Engl J Med.* 2016;374(17):1609–1620.
- Nishimura RA, Otto CM, Bonow RO, et al. 2014 AHA/ACC guideline for the management of patients with valvular heart disease: executive summary: a report of the American College of Cardiology/American Heart Association Task Force on Practice Guidelines. *J Am Coll Cardiol.* 2014;63(22): 2438–2488.

Sample Questions

Questions

Choose the best answer for each question.

1. A 70-year-old woman in the critical care unit develops hypotension 2 days after being hospitalized for acute myocardial infarction. With regard to cardiac function assessment to correct her hypotension, which of the following statements is true?
 - A. She requires fluid bolus because her CVP is low.
 - B. She requires fluid bolus because her cardiac index is low and wedge pressure is low.
 - C. She requires fluid bolus because her cardiac index is normal and wedge pressure is high.
 - D. She requires fluid bolus because her cardiac index is low and wedge pressure is high.
 - E. She requires fluid bolus because her CVP is high.
2. A 20-year-old male involved in a motor vehicle accident presents to the emergency department having been intubated in the field. His blood pressure is 100/70 mm Hg with a heart rate of 80 beats/minute. He has a right femur fracture and bruising of the left thorax. A CT scan of the thorax demonstrates a grade 1 aortic tear and pulmonary contusion and no hemothorax or pneumothorax. What would be your expected management?
 - A. Emergent thoracotomy and open repair of the aorta.
 - B. Placement of a left-sided chest tube
 - C. Pericardiocentesis
 - D. Anti-impulse therapy with blood pressure and heart rate control with interval imaging to confirm no change in grade.
 - E. Placement of a thoracic aortic endograft.
3. A 38-year-old woman with no significant medical or surgical history presents to your office with general malaise and anemia over the last 2 weeks. Your examination reveals a normal appearing

woman and her general examination is unremarkable; however, you note a 20-mm Hg difference in systolic blood pressure between the left and the right arms. A CRP is sent and is found to be elevated. You plan to do more testing, but what is your presumed diagnosis at this time?

- A. GCA
 - B. Fibromuscular dysplasia
 - C. Atherosclerosis
 - D. Aortic dissection
 - E. TA
4. A 40-year-old man is referred to your office after his primary care physician noted a bulge in the upper portion of the esophagus along the posterior wall on a GI report. The patient states he has been having some mild problems associated with swallowing. You suspect a vascular anomaly. Which of the following anatomic variability do you suspect?
- A. A separate origin of the left vertebral of the aorta
 - B. The right subclavian arising distal to the left subclavian artery
 - C. The left common carotid originating off the innominate artery
 - D. The right vertebral originating off the right subclavian
 - E. The left subclavian originating off the aortic arch
5. Insertion of a pulmonary artery catheter can help to measure cardiac output and provide valuable information. However, complications of pulmonary artery catheter include
- A. Hemoptysis, pneumothorax, and infective endocarditis
 - B. Acute mitral regurgitation
 - C. Pyogenic pericarditis
 - D. Respiratory insufficiency and cardiac arrhythmias
 - E. Congestive heart failure

Answers and Explanations

1. Answer: B

CVP measurement is not reliable in a patient with heart disease. Usually, patients who have heart failure because of chronic conditions (e.g., valvular heart disease) or acute problems (e.g., acute myocardial infarction) have elevated PWAP because of inadequate myocardial pump function and diminished cardiac index. However, the caution about the integration of myocardial compliance, wedge pressure, and cardiac index is often forgotten in the setting of acute cardiac dysfunction. For example, a patient who has an acute myocardial infarction, a cardiac index of 1.8 L/min/m^2 , and a wedge pressure of 6 mm Hg is hypovolemic. This patient's edematous infarcted myocardium may require filling pressures greater than the "normal" wedge pressure of 12 to 15 mm Hg to stretch the myocardium sufficiently to generate adequate cardiac output. Conversely, another patient who has an acute myocardial infarction may have a cardiac index of 1.8 L/min/m^2 , but a wedge pressure of 25 mm Hg. This patient is clearly in pulmonary edema and will benefit from a reduction in the filling pressures of the left ventricle to allow improved

coronary perfusion of the critical areas of subendocardial myocardial muscle mass. For more information on this topic, please see the section on Physiology: Cardiac Function and Its Assessment.

2. Answer: D

The patient has suffered from BAI. He has a type 1 tear, which is an intimal tear. This type of injury can be managed nonoperatively with heart rate and blood pressure control and serial imaging. Both an emergent thoracotomy and repair of the aorta and placement of a thoracic endograft would be inappropriate for this injury. The patient has no evidence of cardiac injury or lung injury; therefore, placement of a chest tube and pericardiocentesis would also be unnecessary. For more information on this topic, please see the section on Blunt Aortic Injury.

3. Answer: E

This woman is suffering from TA. It is an inflammatory disorder of the aorta that typically affects women younger than 40 years. Signs and symptoms that can be associated with Takayasu are claudication of the extremities, decreased pulsation of one or both brachial arteries, a difference of at least 10 mm Hg in systolic blood pressure between arms. CRP can be elevated in both giant cell and TA. The difference is that GCA typically occurs in women older than 50 and has signs and symptoms dissimilar to TA. Fibromuscular dysplasia can affect young women; however, it usually affects the renal arteries or carotids. This is a young woman who has no medical or surgical conditions; therefore, atherosclerosis would be unlikely to be a cause. Aortic dissection would not be a likely choice because the woman has no history or suggestion of being at high risk for a dissection. For more information on this topic, please see the section on Aortitis.

4. Answer: B

This patient has an aberrant right subclavian artery. It is a congenital anomaly in which the aberrant right subclavian artery usually arises just distal to the left subclavian artery and crosses in the posterior portion of the mediastinum on its way to the right upper extremity. Occasionally leading to dysphagia, the course of the artery behind the esophagus is seen in 80% of these cases, between the esophagus and the trachea in 15%, and anterior to the trachea or main stem bronchus in 5%. This is not seen with the other choices described. A separate origin of the left vertebral artery off the aortic arch is incorrect. The left vertebral artery is typically identified between the origins of the left CCA and the left subclavian artery. This is noted in approximately 0.5% to 6% of individuals. A bovine arch is described as the left common carotid originating off the innominate artery. This is seen in 7% to 20% of the population. The right vertebral off the right subclavian and the left subclavian off the aortic arch represent normal anatomy. For more information on this topic, please see the section on Anatomy under the heading Diseases of the Great Vessels.

5. Answer: A

The safest approach to introducing a pulmonary artery catheter is using the right internal jugular vein. The introducer can be placed under ultrasound guidance, lessening the risk of pneumothorax. Perforation of the pulmonary artery with massive hemoptysis can occur and should be used especially carefully in

patients with clotting abnormalities. If the catheter is in place for more than 3 days, the risk for infectious endocarditis increases. Cardiac arrhythmias can be caused by the catheter passing through the right ventricle, but this should not increase the risk of respiratory insufficiency or cause congestive heart failure. Pyogenic myocarditis is rare and usually seen in infants or young children with sepsis. For more information on this topic, please see the section on Physiology: Cardiac Function and Its Assessment.

Diseases of the Vascular System

James B. Alexander, Jessica Beth O'Connell, Roman Nowygrod, and Matthew R. Smeds

ARTERIAL DISEASE

Anatomy

The vascular system consists of a network of branching, interconnected blood vessels that conduct the blood flow to and from the heart and throughout the body. The components of the vascular system are divided into arteries, veins, and lymphatics. These are not passive conduits but dynamic and responsive tissues that continuously interact with the blood elements and are under endocrine and neural influences. The three layers of the arterial wall are the intima, media, and adventitia (Figure 26-1). The internal elastic lamina separates the intima from the media, and the external elastic lamina separates the media from the adventitia.

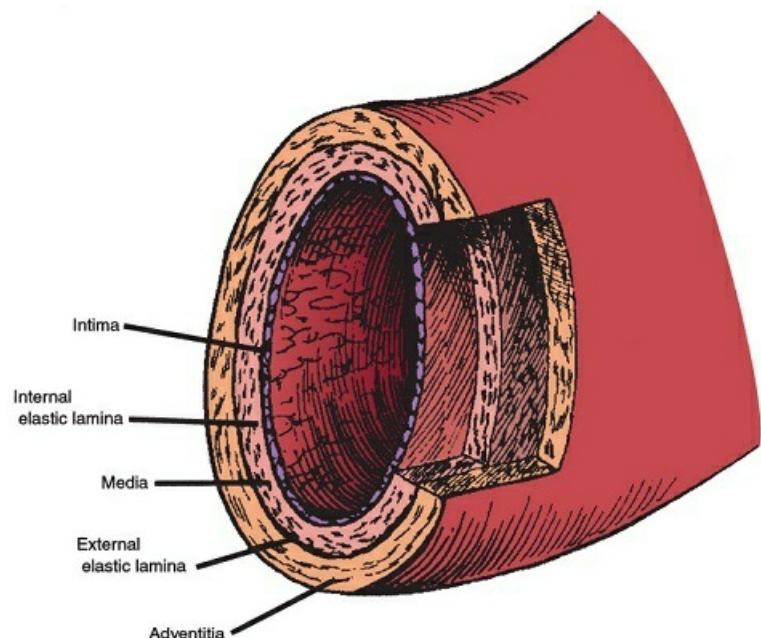

Figure 26-1 Layers of the arterial wall.

The endothelium, which is derived from hemangioblasts, lines the inner aspect of the intima. Given the large number of blood vessels, the collective mass of endothelial cells is greater than that of the liver. The endothelial layer is responsive both to cellular and soluble blood components and to the dynamics of blood

flow. The endothelium functions as an antithrombotic surface that expresses proteins C and S, antithrombin 3, prostacyclin, thrombomodulin, heparin, and tissue plasminogen activator (tPA). Conversely, it also modulates hemostasis by contributing von Willebrand factor, thromboxane, coagulation factor V, and platelet-activating factor. Endothelial cells generate vasoactive agents such as nitric oxide, which results in vasodilation and angiotensin-converting enzyme, facilitating vasoconstriction. They also have low-density lipoprotein receptors on their surface and produce lipoprotein lipase. In addition, they are an important source of growth factors such as platelet-derived growth factor, which modulates their interactions with the cellular elements of the blood.

The media is the thickest layer of the arterial wall. It is composed chiefly of smooth muscle cells, along with a connective tissue matrix that includes elastin, collagen, and proteoglycans. The smooth muscle cells are predominantly aligned circumferentially around the lumen such that contraction will produce vasoconstriction and relaxation will yield dilation. The smooth muscle cells and surrounding matrix are organized into discrete bundles or lamellae. Larger vessels, which have more lamellar units stacked in cross section, have their own blood supply, the vasovasorum, which penetrates from the adventitia. Arteries with fewer lamellar units are oxygenated directly by a diffusion of blood-borne oxygen from within the lumen.

The adventitia is the outermost layer. It extends beyond the external elastic lamina and is composed of connective tissue, fibroblasts, capillaries, and neural fibers. The adventitia is rich in collagen. It is the site of vessel nutrition and neural innervation. Despite its thin and fragile appearance, it is important in containing hemorrhage after trauma or aneurysmal rupture.

Atherosclerosis

The most common cause of arterial stenosis and occlusion is atherosclerosis, a degenerative disease that is characterized by endothelial cell dysfunction, inflammatory cell adhesion and infiltration, and the accumulation of cellular and matrix elements. These processes lead to the formation of fibrocellular plaques. In the end stages of the disease, advanced plaques impede blood flow (Figure 26-2) and lead to the chronic syndromes of angina pectoris in the heart, intermittent claudication in the legs, and organ-specific syndromes such as renovascular hypertension. More sudden events (e.g., myocardial infarction [MI], stroke, atheroembolism) are caused by unstable plaques that may rupture into the arterial lumen causing acute thrombosis at the plaque, or distal emboli.

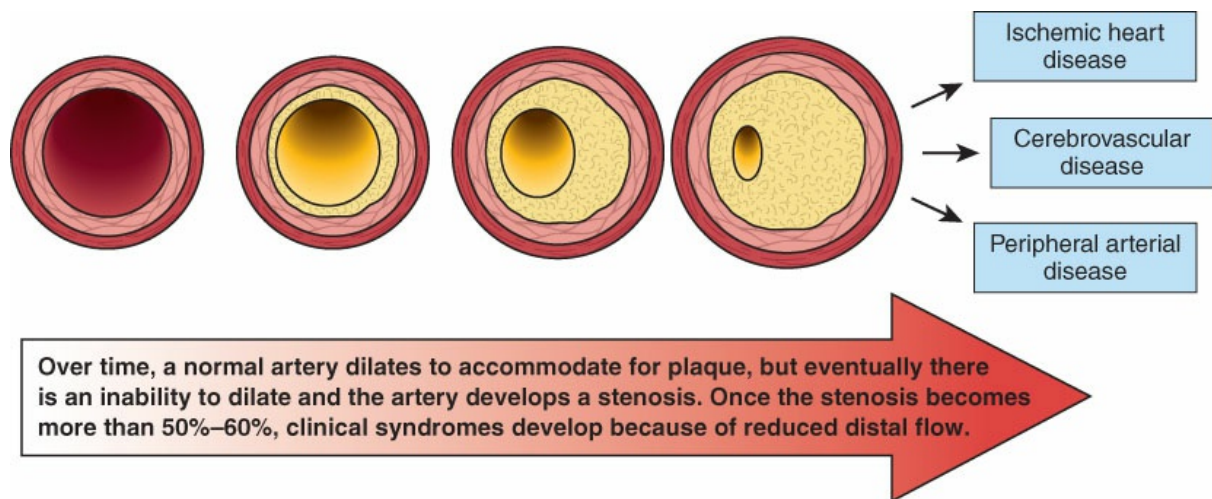

Figure 26-2 Time course of human atherosclerosis.

Risk factors for the development of atherosclerosis include cigarette smoking, hypertension, abnormalities in cholesterol metabolism (elevated levels of low-density lipoprotein and depressed levels of high-density lipoprotein), diabetes mellitus, obesity, coagulation disorders, and regions of turbulence within the arterial circulation. It appears that smoking is a greater risk factor for peripheral atherosclerosis than for coronary atherosclerosis. The common thread is that all these factors cause injuries to the arterial wall. The Framingham Study has shown that the presence of multiple risk factors compounds the risk (Figure 26-3).

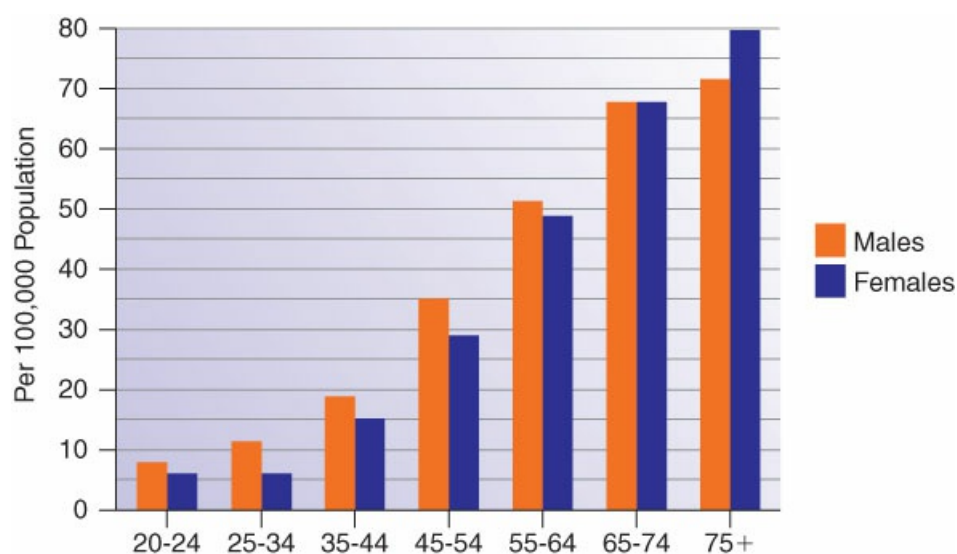

Figure 26-3 Risk factors and age. Risk factors are both modifiable and nonmodifiable. Smoking, hypertension, diabetes, lipid disorders, obesity, and sedentary lifestyle are cumulative risk factors that increase with age.

The first signs of atherosclerosis may appear early in adolescence as lipid- and macrophage-laden fatty streaks on the endothelial surface. These lesions progress to fibrous plaques consisting of macrophages encapsulated by collagen and elastin. As the fibrous plaque matures, regions within the plaque become necrotic and eventually rupture, leading to plaque ulceration. Within these complex plaques, regions of microcalcification develop and can progress to significant calcium deposits.

Although atherosclerosis is usually considered a systemic disease, plaques tend to localize in specific

regions. The most common sites of atherosclerotic plaques are within the coronary arteries, the carotid bifurcation, the proximal iliac arteries, and the adductor canal region of the distal superficial femoral arteries. Regions of arterial bifurcation are also predisposed to the development of atherosclerotic plaques because of turbulence at the flow divider that results in regions of low shear stress and flow stagnation (Figure 26-4). This stasis allows greater contact time between the vessel wall and lipids and other atherogenic factors in the blood.



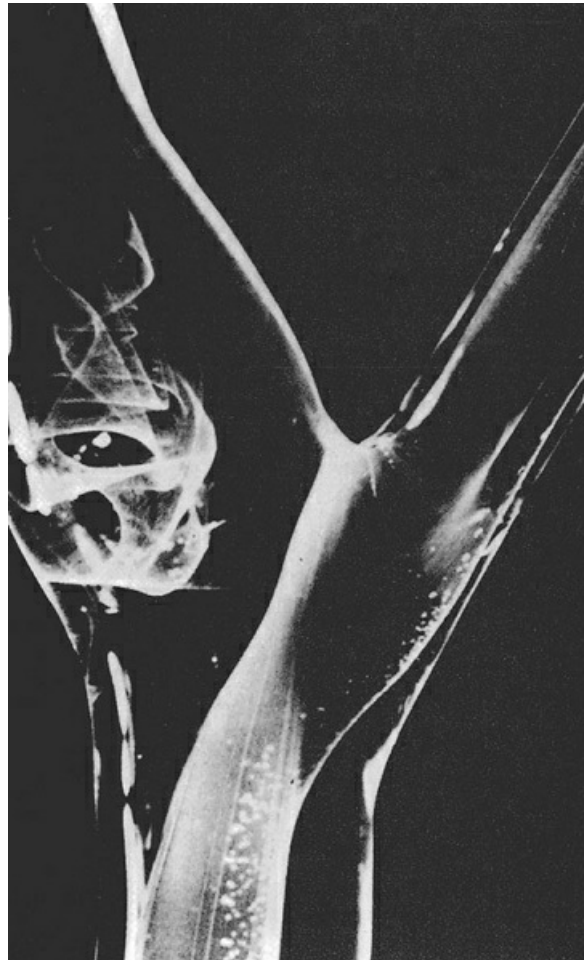

Figure 26-4 Glass model of the carotid bifurcation. Hydrogen gas bubbles show the streamlining of flow fields at the carotid flow divider and the complex counterrotating helical pattern at the arterial wall opposite the flow divider. (Reprinted from Zarins CK, Glagov S. Arterial wall pathology in atherosclerosis. In: Rutherford RB, ed. *Vascular Surgery*. 4th ed. Vol 1. Philadelphia, PA: WB Saunders; 1996:214. Copyright © 1996 Elsevier. With permission.)

Common sequelae of atherosclerosis are (1) MI or angina pectoris as a result of coronary atherosclerosis; (2) transient ischemic attack (TIA) or stroke as a result of carotid bifurcation atherosclerosis; and (3) lower-extremity ischemia that can cause difficulty in walking (claudication), rest pain, or gangrene. Less common clinical presentations are renal hypoperfusion caused by renal artery stenosis and small bowel ischemia due to mesenteric stenosis or occlusion. The symptoms of arterial stenosis are caused by either gradual, progressive occlusion from an enlarging plaque that limits distal flow, or by sudden thrombosis of the artery superimposed

on an underlying plaque. Sudden arterial occlusion does not allow for the development of collateral arterial channels, but gradual stenosis of the artery may allow for the development of arterial collaterals to maintain distal perfusion. Plaque ulcerations often become a nidus for platelet deposition and thrombus formation. Distal embolization of this material may produce an acute occlusive event and sudden onset of symptoms.

Atherosclerosis is a progressive disease manifested by the development of symptomatic ischemic syndromes. The best way to retard its progression is to modify atherosclerotic risk factors. Programs that use a combination of risk factor modification and specific pharmacologic agents that retard the progression of atherosclerosis, such as antiplatelet agents, β -blockers, statins, antihypertensives, and nutritional supplementation, have been shown to dramatically reduce the incidence of cardiovascular events. Exercise has a protective effect by increasing the level of high-density lipoproteins, which enhance the transport and metabolism of other lipids.

Aneurysms

An aneurysm is a focal dilation of an artery to more than one-and-a-half times its normal diameter. Aneurysms may be either “true” aneurysms, which include all three layers of the arterial wall, or “false” aneurysms (pseudoaneurysms), which do not include all three layers of the arterial wall and occur secondary to trauma, infection, or disruption of an arterial bypass anastomosis. Many times the outer wall or the capsule of a pseudoaneurysm is only a thickened fibrous membrane. Aneurysms are also classified by their shape. A fusiform aneurysm is diffusely dilated, whereas a saccular aneurysm is an eccentric outpouching of an otherwise normal-appearing artery (Figure 26-5).

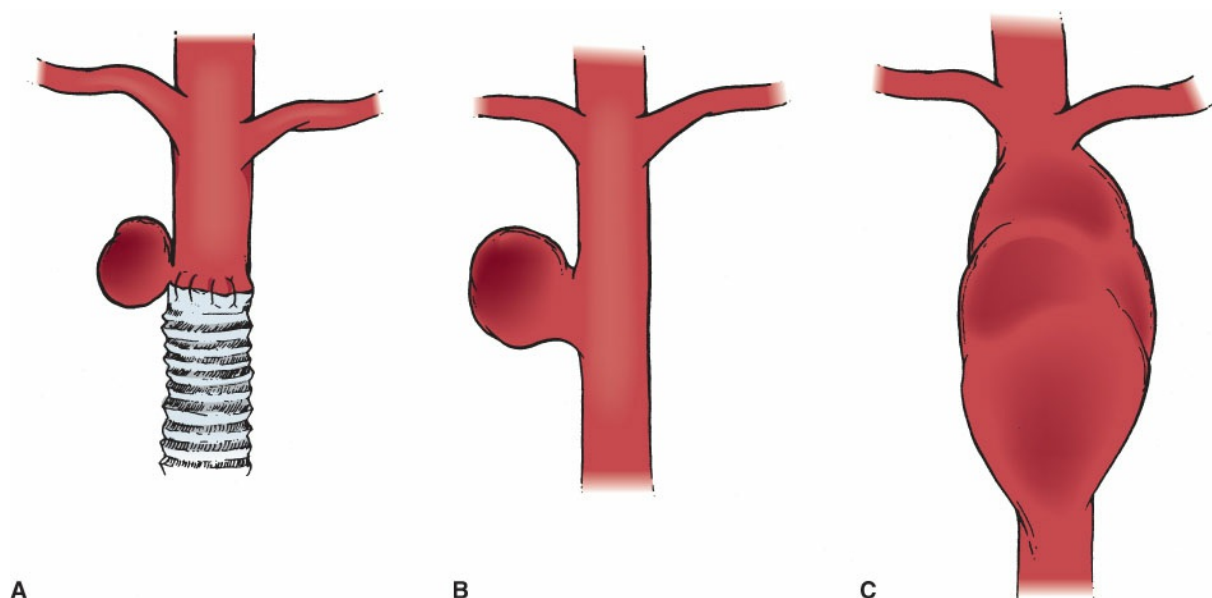

Figure 26-5 Classification of aneurysms. A, Pseudoaneurysm. B, Saccular atherosclerotic aneurysm. C, Fusiform atherosclerotic aneurysm.

Aneurysms may occur in any location within the arterial tree, but are most common in the infrarenal aorta, iliac arteries, and popliteal arteries (Table 26-1). Aneurysms also have a predilection to form at arterial branch points. It is estimated that 3% of all men older than 70 years of age have an aortic aneurysm, but

patients with high-risk factors may have an incidence of up to 10%. Aneurysmal formation is a systemic and familial disease. A patient with one popliteal aneurysm has more than a 50% chance of having an aneurysm in the contralateral popliteal artery and a 50% chance of harboring an abdominal aortic artery (AAA). Approximately 20% of patients with AAAs have a first-degree relative with the same disease.

TABLE 26-1 Localization and Incidence of Abdominal Aneurysms

Location of Aneurysm	Incidence
Abdominal aorta	1.5%–3.0%
Common iliac artery	20%–40% present with AAA 0.03% isolated, without AAA
Splenic artery	0.8% 60% of all splanchnic artery aneurysms
Renal artery	0.1%
Hepatic artery	0.1%
Superior mesenteric artery	0.07%
Celiac axis	0.05%

AAA, abdominal aortic aneurysm.

The majority of aneurysms are associated with atherosclerosis. Although the precise etiology is not known, atherosclerosis may impair the diffusion of nutrients and predisposes to metalloproteinase-mediated arterial wall degeneration. Recent studies have demonstrated increased levels of matrix-metalloproteinase-2 (MMP-2) and MMP-9 in early AAA, and an abundance of MMP-9 levels in patients with larger AAA. The poorly developed vasovasorum of the infrarenal aorta likely contributes to this effect, explaining the predilection of aneurysm formation in this location. Less common causes of aneurysm formation include connective tissue disease (Marfan's syndrome, Ehlers-Danlos syndrome), infection (mycotic aneurysm), cystic medial degeneration, disruption of anastomotic connections (anastomotic pseudoaneurysm), and trauma (traumatic pseudoaneurysm) (Table 26-2).

TABLE 26-2 Etiology of Aneurysmal Disease

Congenital
Idiopathic
Tuberous sclerosis
Turner's syndrome
Poststenotic dilation (e.g., aortic coarctation)
Inherited abnormalities of connective tissue
Marfan's syndrome
Ehlers-Danlos syndrome
Cystic medial necrosis
Dissection

Infection
Mycotic
Posttraumatic
Infection of existing aneurysm
Inflammatory
Aneurysms that enlarge/rupture during pregnancy
Splenic artery
Mesenteric vessels
Renal artery
Aneurysms associated with arteritis
Takayasu's disease
Giant cell arteritis
Polyarteritis nodosa
Systemic lupus erythematosus
Pseudoaneurysm
Nonspecific aortic aneurysms: "atherosclerotic"

The most serious complication of aneurysms is their propensity for enlargement and rupture. The growth rate of aneurysms is variable; although most AAAs enlarge at an average rate of approximately 0.3 cm/year, the range of expansion rates is wide; some aneurysms double in size over a few months. The size of an aneurysm is important because the risk of rupture is diameter dependent. According to a modification of the law of Laplace, the larger and thinner an aneurysm grows, the higher its tangential wall stress (J):

$$J = P \times r/t,$$

where P is the pressure, r is the radius, and t is the tension.

As the diameter increases at the aneurysmal portion of the artery, the velocity of the blood flow decreases, which can also result in thrombus formation along the wall. Such thrombi can embolize to the more distant arterial circulation, especially when they occur in peripheral aneurysms.

Clinical Presentation of Aneurysms

Aneurysms are often discovered as asymptomatic pulsatile masses on routine physical examination or during diagnostic tests, such as ultrasound, computed tomography (CT) scan, or MRI performed for other conditions. Approximately 20% of aneurysms cause symptoms, including pain, thrombosis, distal embolization, or rupture, which is the most life-threatening occurrence (Figure 26-6). The clinical presentation reflects the location of the aneurysm. Abdominal and thoracoabdominal aortic aneurysms tend to be discovered during routine examination; when such aneurysms rupture, they present as a clinical catastrophe with acute back pain and hemodynamic collapse. Popliteal and femoral aneurysms rarely rupture but laminated thrombus along the wall can dislodge and embolize into the arteries of the calf and foot, causing acute arterial ischemia. This is likely due to the constant motion of the vessel with the movement of the associated joint. Extracranial carotid artery aneurysms, which are relatively rare, may cause cerebrovascular ischemia, including TIA or stroke, when they embolize.



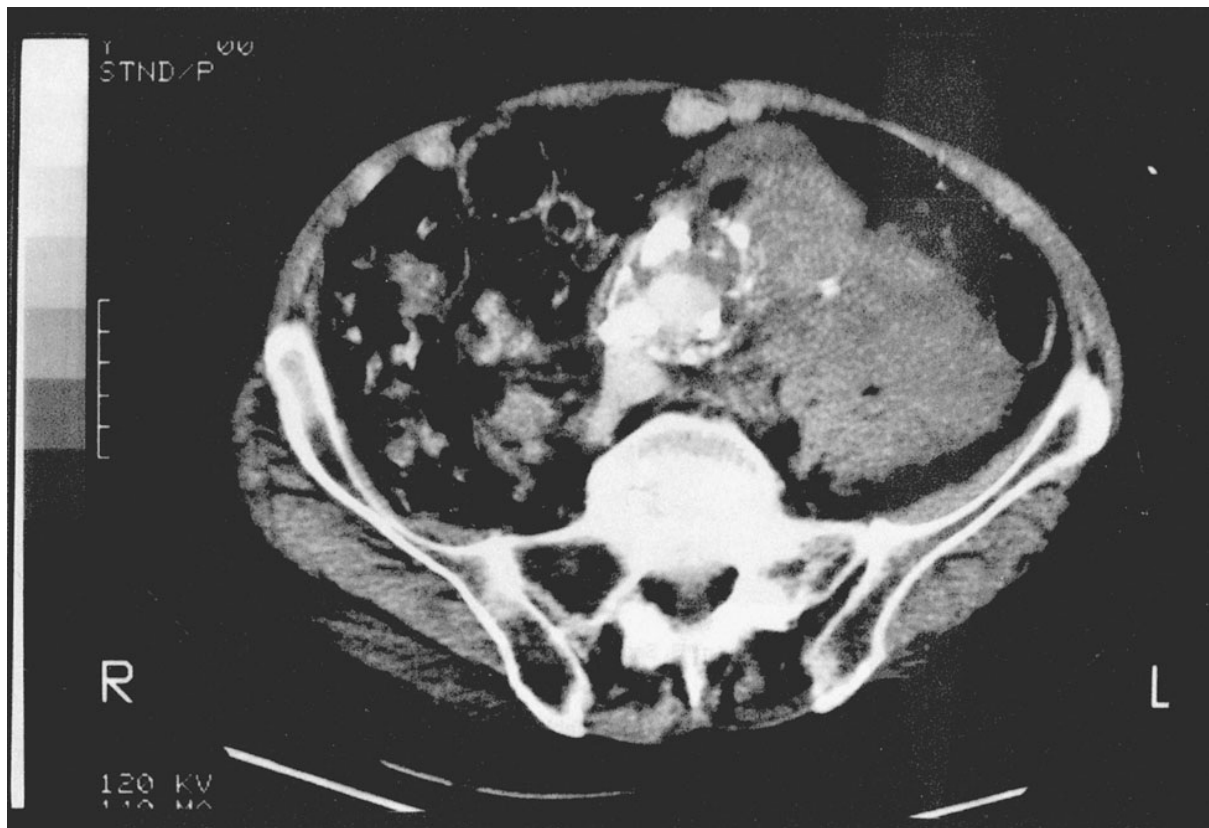

Figure 26-6 Computed tomography scan of a calcific abdominal aortic artery with a contained rupture into the left retroperitoneum.

As noted previously, the diagnosis of aortic and peripheral artery aneurysms is often made during a routine physical examination. If an aneurysm is suspected, the patient should undergo a diagnostic evaluation. The best and most cost-effective screening test for most aneurysms is ultrasonography. A well-performed ultrasound assesses the size and general location of the aneurysm with more than 95% accuracy. If the diagnosis of AAA of significant size is established, the patient should undergo CT scanning to evaluate the full extent of the aneurysm, its precise location (infrarenal or suprarenal), and better assess the need for intervention. In the past, most AAAs were further evaluated with invasive contrast angiography, but because of improvements in the performance and interpretation of CT scans, most patients proceed to operation without angiography. CT angiography is also advised for peripheral artery aneurysms to plan the arterial reconstruction.

Treatment of Aortic Aneurysms

The natural history of AAA is to enlarge and rupture; as a consequence, patients with large AAA have a greatly decreased life expectancy compared with age-matched controls. The risk of rupture is directly related to the diameter of the aneurysm; most clinical studies show that a 4-cm AAA has an annual risk of rupture of <1% (5-year risk of rupture is 5% to 6%), but the annual rate increases to more than 10% when the AAA reaches 6 cm (Figure 26-7).

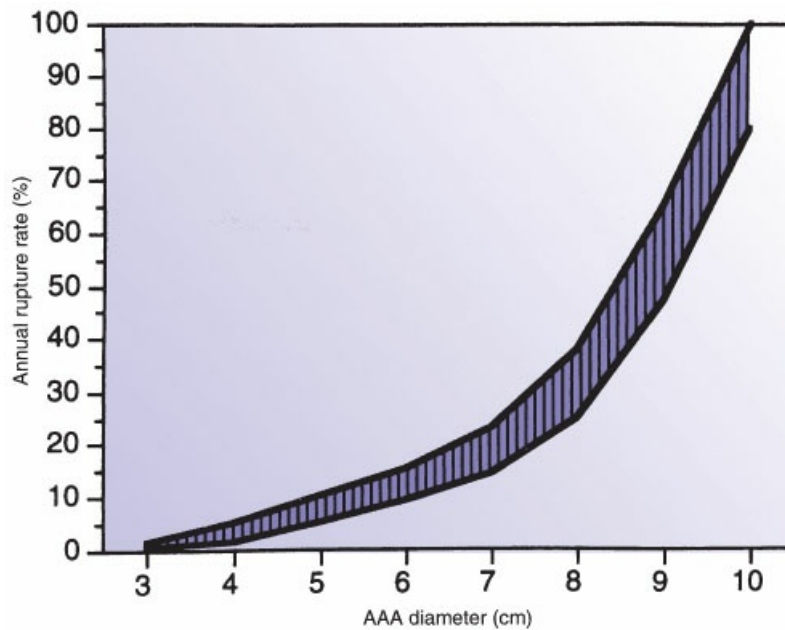

Figure 26-7 The annual risk of aneurysm rupture according to size. AAA, abdominal aortic artery. (Reprinted with permission from Sampson LN, Cronenwett JL. Abdominal aortic aneurysm. *Probl Gen Surg.* 1995;2:385–417.)

The treatment of smaller aneurysms is being carefully studied. Two studies, the United Kingdom Small Aneurysm Trial and the VA Cooperative Small Aneurysm study, demonstrated equivalent “all cause” mortality in patients with asymptomatic AAA between 4 and 5.5 cm, whether they were treated medically or surgically. Another study evaluated the role of endovascular treatment of small (<5 cm) AAAs and found that there was no advantage to the treatment of these small aneurysms compared to observation. This would indicate that men may be followed if their AAAs are asymptomatic and <5.0 to 5.5 cm. In contrast to this recommendation, women have a fourfold increased risk of rupture in aneurysms >5 cm. A >5-cm aneurysm represents a proportionately greater enlargement due to the smaller initial size of the female aorta. It is generally recommended that “good-risk” women with AAA >4.5 cm be considered for repair.

The elective open surgical treatment of AAAs is usually accomplished with a midline abdominal or left flank retroperitoneal incision. Advantages of the retroperitoneal incision are ease of access to the perirenal and suprarenal aorta and decreased postoperative pulmonary dysfunction. It is a particularly useful alternative approach for those patients that have a “hostile abdomen” secondary to previous intraperitoneal operations or inflammatory aneurysms. Disadvantages of the retroperitoneal approach include slightly more difficult access to the right iliac system and inability to evaluate the intraperitoneal contents.

During the operative approach, the normal infrarenal aorta and distal arteries are dissected and isolated. After heparinization, the aorta is clamped and the aneurysm incised. A prosthetic graft is sewn in place and covered with the residual aneurysm sac (Figure 26-8). Aneurysms that involve the more proximal (suprarenal) portions of the abdominal or thoracic aorta are technically more challenging, requiring suprarenal or supraceliac clamping and risk renal and intestinal ischemia, but good results are consistently reported in modern series. The operative mortality for elective repair of an infrarenal AAA is <3% to 5% in good-risk patients, but a thoracoabdominal aneurysm repair has a higher operative mortality.

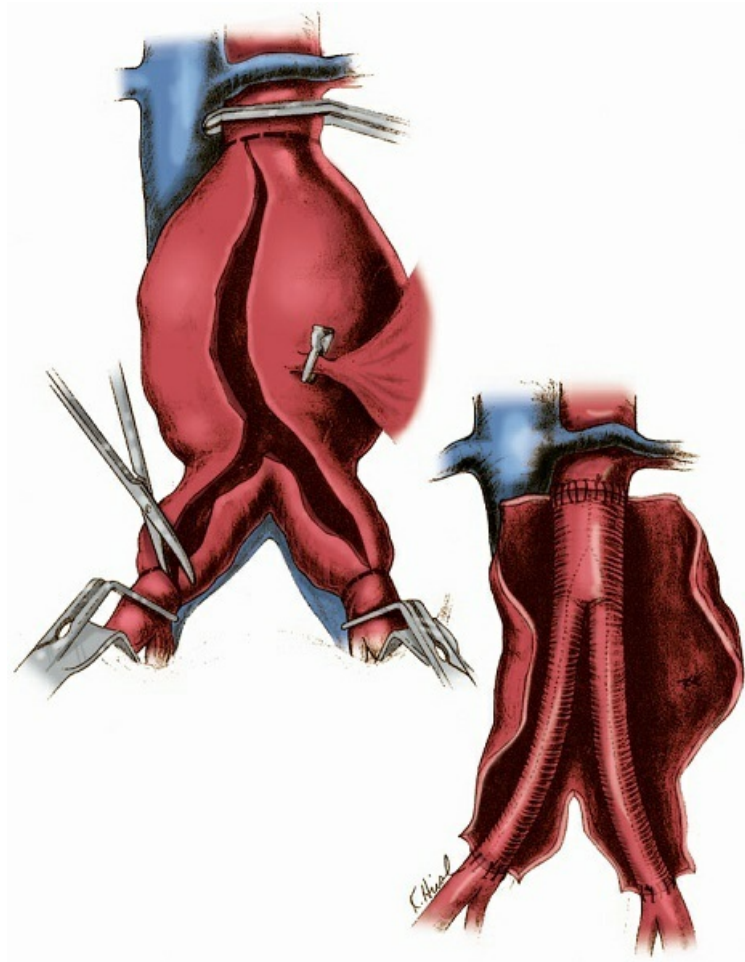

Figure 26-8 Repair of an abdominal aortic artery and a bilateral iliac artery aneurysm with an aortoiliac bypass graft. (Reprinted from Zarins CK, Gewertz BL. Aneurysms. In: Zarins CK, Gewertz BL, eds. *Atlas of Vascular Surgery*. 1st ed. New York, NY: Churchill Livingstone; 1989:51. Copyright © 1989 Elsevier. With permission.)

The evolution of sophisticated catheter techniques and devices has led to the development of the endovascular graft as an alternative to traditional operative AAA repair. Endografts have now become the standard of care for many aneurysms. The procedure involves placing a bifurcated prosthetic graft with wire supports that attach to the uninvolved aorta above the aneurysm and to the iliac vessels distal to the aneurysm. The graft is initially loaded into a delivery catheter and introduced from a remote access site in the femoral artery into the infrarenal aorta and iliac arteries (Figure 26-9). The attachment to the aorta and the iliac vessels is accomplished through outward radial force of self-expanding stents or hooks that embed in the aortic wall. Endovascular repair of AAAs has been shown to be associated with decreased perioperative mortality, decreased blood loss, a shortened hospital stay, and a more rapid return to normal activity. Recent studies have also shown decreased short-term mortality with endovascular repair (~1.5%) compared to conventional open aortic repair (~3%). Endografts with branches to the internal iliac, renal, and mesenteric arteries are increasingly being used and have significantly reduced the procedural mortality.

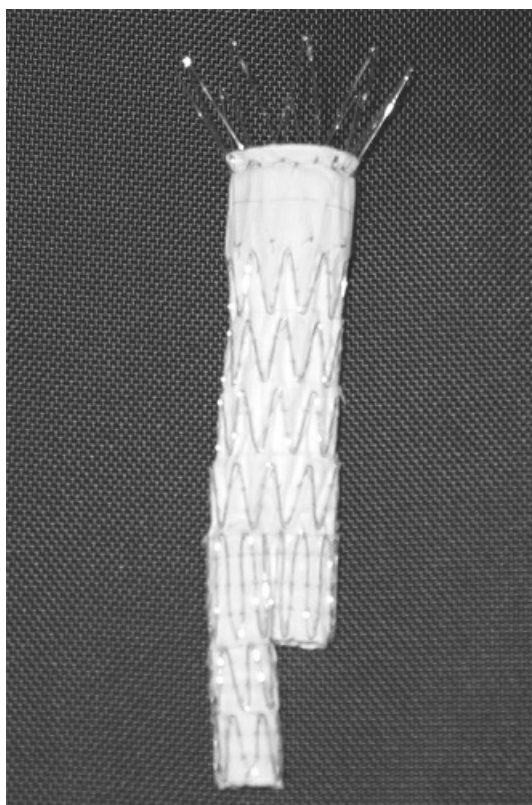

Figure 26-9 Example of an endovascular aortic stent graft. There is a main body of the graft that is implanted in the aorta just below the renal arteries and then limb extensions that are intussuscepted into the gates for extension into the iliac arteries. The distal aspect of the extension limbs comes in multiple diameter sizes to allow for the treatment of different-sized iliac arteries. (Reprinted with permission from Porrett PM, Atluri P, Karakousis GC, et al. *The Surgical Review: An Integrated Basic and Clinical Science Study Guide*. 4th ed. Philadelphia, PA: Wolters Kluwer; 2016.)

The disadvantages of endovascular repair include the need for regular follow-up requiring annual abdominal ultrasound or CT scans, an increased rate of secondary interventions to correct problems with the fixation of the aortic graft, leakage of blood into the aortic aneurysm sac, and the risk of renal dysfunction secondary to the contrast agents used for visualization of the graft.

Patients who have rupture of an aneurysm will succumb unless they are immediately treated. Those patients with the classic triad of back pain, hypotension, and a pulsatile abdominal mass should be taken to the operating room immediately for repair. These patients should be judiciously resuscitated with fluid and blood products while being prepared for operation. Current practice is a technique of “permissive hypotension” with a restriction of volume resuscitation such that the blood pressure is titrated to maintain a systolic blood pressure between 70 and 80 mm Hg with monitoring of mental status and organ perfusion. This technique strives to minimize ongoing blood loss through the aortic defect. Despite advances in surgical critical care, the 30-day mortality of open ruptured aneurysm repair remains as high as 40% to 70%. Many survivors have major complications, including renal dysfunction, MI, bowel ischemia, cerebrovascular accident (CVA), and hernias. Endografts are being increasingly used to repair ruptured AAAs with improved results (reduction in mortality to 20% to 30%), especially in those centers that perform a large number of elective

AAA endografts.

Complications of Aortic Aneurysm Repair

Immediate complications after elective repair of aortic aneurysms include MI, renal failure, colonic ischemia, distal emboli, and hemorrhage. Long-term complications include aortic graft infection, aortoenteric fistula, and graft thrombosis. Gradual disruption of the proximal or distal anastomotic suture lines, unassociated with infection, may cause anastomotic pseudoaneurysms to form.

After aortic repair, colonic ischemia can result from the disruption of pelvic arterial collateral flow, ligation of the inferior mesenteric artery, or perioperative hypotension. The patient with postoperative colonic ischemia usually presents with colonic emptying, bloody diarrhea, or abdominal pain. Patients who experience diarrhea immediately postoperatively, with or without blood, should undergo sigmoidoscopy to further evaluate the sigmoid colon and rectum. If the colon is frankly infarcted, the affected colonic portion should be resected and a colostomy performed. If the colon inner lumen appears ischemic but without frank necrosis, the patient is treated with blood pressure support and broad-spectrum antibiotics. Frequent repeat sigmoidoscopy is used to ensure that the ischemia has not progressed to frank necrosis. As with all complications, prevention is far more desirable than treatment after the fact. Colonic ischemia can be prevented by reimplanting a patent inferior mesenteric artery into the prosthetic graft in patients anatomically predisposed to poor colonic blood flow.

Graft infection following open repair and prosthetic graft replacement is a devastating complication with a mortality exceeding 50%. Any patient with a history of aortic graft implantation presenting with sepsis should be urgently evaluated by blood cultures, indium-111-labeled whole blood count scanning, and most definitively by CT scanning to search for perigraft fluid. Treatment consists of graft removal and extra-anatomic bypass in clean fields to restore pelvic and lower-extremity perfusion. Other treatment options include systemic antibiotics, *in situ* prosthetic graft replacement, or autogenous replacement.

Aortoenteric fistula is another serious late complication of AAA replacement with prosthetic grafts. This complication most commonly presents with sudden upper gastrointestinal (GI) bleeding ("herald bleed"), which may be limited in quantity initially. CT scans or bleeding scans are often inconclusive. The best diagnostic procedure is direct evaluation with upper endoscopy, using an orally placed colonoscope. Since communication generally occurs between the third portion of the duodenum and the proximal aortograft anastomosis, it is important that the endoscopist fully evaluate the entire duodenum. Endoscopic findings can vary from an irregular erythematous region in the third portion of the duodenum to the observation of the aortic graft through an erosion in the duodenal wall.

Prompt surgery is the procedure of choice. Because there continues to be a controversy among vascular surgeons as to the precise etiology of this complication, the specific findings at surgery and the surgeon's experience strongly influence treatment. Treatment generally entails duodenal repair, graft removal, and extra-anatomic bypass or, in select patients, simple repair of the duodenum and *in situ* aortic graft replacement with a nonprosthetic graft such as cryopreserved aorta.

Endoleak is a complication associated with the endovascular repair of aortic and iliac aneurysms. An endoleak represents leakage of blood into the aneurysm sac. Endoleaks are classified as types I to IV. A type I endoleak represents a leak at either the proximal or distal attachment site. This is associated with a high rate

of expansion and rupture, and should be repaired with either placement of an additional stent graft or replacement of the endovascular graft with an open repair. A type II endoleak represents persistent flow into and out of the aneurysm sac from lumbar or inferior mesenteric arteries. Generally, type II endoleaks are not treated unless there is expansion of the aneurysm sac or symptoms. Type III endoleaks occur from a modular disconnection between components of the stent graft or a tear in the fabric of the graft. They should be repaired when identified. A type IV endoleak is due to diffusion of blood and serum through the graft and generally will resolve once anticoagulation is reversed at the conclusion of the surgical procedure.

Peripheral Aneurysms

Popliteal artery aneurysms classically cause either distal emboli or thrombosis. Such distal emboli may cause “blue toe syndrome,” in which a mural thrombus embolizes to the digital vessels of the foot, resulting in localized thrombosis and gangrene. Complete thrombosis of a popliteal artery aneurysm has a poor prognosis and a 50% amputation rate. The morbidity rate is high because a popliteal artery aneurysm generally thromboses only after it has showered multiple emboli to the lower extremity, thrombosing the outflow vessels. This sequence has prompted the initial use of angiography and thrombolytic therapy to lyse the obstructed outflow vessels before arterial reconstruction. Popliteal aneurysms should be considered for repair if they exceed 2 cm in diameter, if there is evidence of thrombus formation in the aneurysm, if there is distal embolization, or if there is compression of the nearby structures causing deep vein thrombosis or nerve pain. Preoperative angiography (computed tomographic angiography (CTA) or magnetic resonance arteriography [MRA]) is essential for planning the reconstruction and/or delivery of thrombolytic (clot-dissolving) therapy to recanalize thrombosed distal vessels.

Popliteal aneurysm repair can be accomplished with either open surgery or a covered stent graft. The preferred surgical conduit is saphenous vein graft, because of its superior patency record for below-the-knee (BKA) revascularization. Popliteal aneurysms can also be treated with covered stent grafts, especially in high-risk patients or in patients whose popliteal aneurysm only involves the region of the popliteal artery proximal to the knee joint. This less-invasive approach can often have excellent initial technical results, but do not have long-term patency rates comparable to open repair.

Femoral artery aneurysms are less morbid than popliteal aneurysms because they embolize and thrombose less frequently. Treatment involves interposition bypass grafting as stent grafts across this high-movement, high-stress region are not recommended because of the high risk of stent fracture and thrombosis.

Aortic Dissection

Aortic dissection is one of the most common aortic diseases; it results from a tear in the intima into the media of the aortic wall. This tear is a result of weakening in the wall due to trauma from hypertension, structural changes from atherosclerosis, or other diseases such as Marfan’s and Ehler-Danlos syndromes that predispose to medial degeneration and disruption. Once the tear in the aortic wall is created, the dissection can extend (or “propagate”) proximally or distally as a pulsatile blood column traveling through the media of the thoracic and abdominal aorta in the “false” lumen. This creates a “double-barreled” aorta, with the false lumen often occupying 50% or more of the aortic circumference. In some cases, the origins of critical arterial branches can be compromised with ischemia of the spinal cord, intestines, or kidneys. This occurrence complicates repair in

that preservation of flow must be maintained to these critical branches while the flow to the false lumen is corrected. Dissections classically begin in the thoracic aorta and are classified as A or B by their site of origin. Stanford Type A dissections involve the ascending thoracic aorta and may or may not extend into the descending thoracic aorta, whereas Stanford Type B begin in the descending aorta distal to the left subclavian artery and often extend into the abdominal aorta.

Most dissections present with severe acute chest pain described as “tearing.” The pain is differentiated from other cardiac problems by its location, radiation, severity, and timing. Complications from an ascending aortic dissection relate to retrograde or antegrade propagation of the dissection. With retrograde dissection toward the aortic valve, the origins of the coronary arteries can be obstructed, resulting in acute myocardial ischemia. The dissection can also extend into the aortic valve leaflets and result in acute aortic valve insufficiency. The most devastating complication is proximal extension of the dissection into the aortic root and free rupture into the pericardial sac causing cardiac tamponade. Dissection can also extend into the brachiocephalic vessels and cause stroke. The diagnosis of an aortic dissection is confirmed by transesophageal echocardiography, CT scan, or angiography.

Type A dissections are usually managed by emergent surgery. In contrast, many Type B dissections are treated successfully by lowering blood pressure and heart rate and decreasing the velocity of left ventricular contraction (dp/dt) to reduce the stress on the arterial wall. Surgery or aortic stent grafting for Type B dissection is indicated for those dissections that compromise flow in the mesenteric, renal, or iliac arteries producing ischemia of the respective organs. Surgery is also indicated for Type B lesions that form large enough aneurysms that threaten to rupture. Indeed, enlargement of a chronic dissection with aneurysm formation is the main indication for elective repair.

Peripheral Arterial Occlusive Disease

Peripheral arterial disease (PAD) is characterized by occlusions or stenoses (partial occlusions) of the arteries of the lower extremities. Specific symptoms are dictated by the number and severity of occlusions, the degree of collateralization, and the patient’s tolerance to limitations in walking distance.

Stenosis or occlusion of the aorta and iliac arteries (aortoiliac occlusive disease) is more common in adults between 45 and 65 years of age. The predilection to aortoiliac disease is increased by cigarette smoking, hypertension, and hyperlipidemia. Disease confined below the inguinal ligament is known as femoropopliteal occlusive disease. The most common site of disease is the distal superficial femoral artery (SFA) within the adductor (Hunter’s) canal. Femoropopliteal occlusive disease may be asymptomatic unless a patient participates in extensive exercise, because collateral blood flow from the profunda femoris artery can usually provide sufficient foot and calf blood flow at rest. Involvement of the arteries below the popliteal trifurcation is called “tibial occlusive disease.” Tibial occlusive disease is common in patients with diabetes, end-stage renal failure, and advanced age.

Physiology

Large atherosclerotic plaques occlude the arterial lumen, impede blood flow, and diminish blood pressure distal to the stenosis. The loss of pressure caused by a reduction in a vessel’s diameter is described by Poiseuille’s law. While it was originally formulated for a cell-free “Newtonian” liquid and not a cellular fluid

like blood in a pulsatile system, it does provide a reasonable description of the flow dynamics:

$$\Delta P = 8QL\eta/\pi r^4$$

where ΔP is change in pressure, Q is volume of blood flow, L is arterial length, η is density, and r is arterial radius.

The loss in pressure is directly proportional to the volume of blood flow and the arterial length but inversely proportional to the fourth power of the radius. Hence, a reduction in radius has the most profound effect on ΔP . In general, ΔP is small until the reduction in diameter or “stenosis” is reduced by 50% in diameter or 75% in cross-sectional area (Figure 26-10); at that point, pressure and flow past the point of narrowing decrease exponentially with greater narrowing.

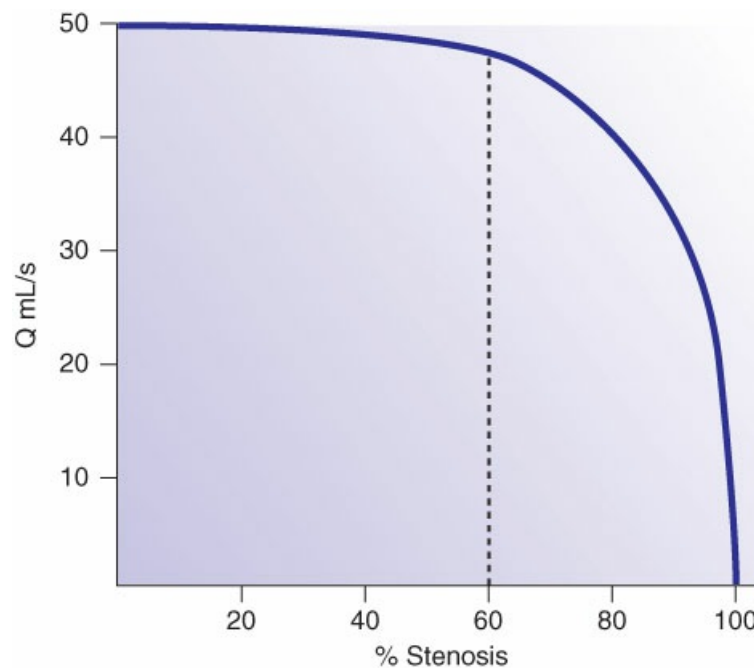

Figure 26-10 Relationship between degree of stenosis and flow. Focal accumulation of plaque occurs at sites of turbulence and reduced shear stress. When plaque forms, reduction in flow occurs only when 60% to 70% of the artery diameter is narrowed.

Enlargement of an atherosclerotic plaque is the leading cause of development of symptoms of peripheral vascular arterial occlusive disease. Studies have shown that as a plaque grows, the vessel initially adapts and enlarges its overall diameter. Once maximal enlargement is attained, this compensation is exhausted, and the luminal area is progressively decreased by the atherosclerotic process (Figure 26-11). Other less common causes of arterial occlusive disease include Buerger’s disease (thromboarteritis obliterans), cystic adventitial disease, iliac endofibrosis, and compression of arteries by aberrant muscular bands (e.g., popliteal artery entrapment syndrome and cervical rib).

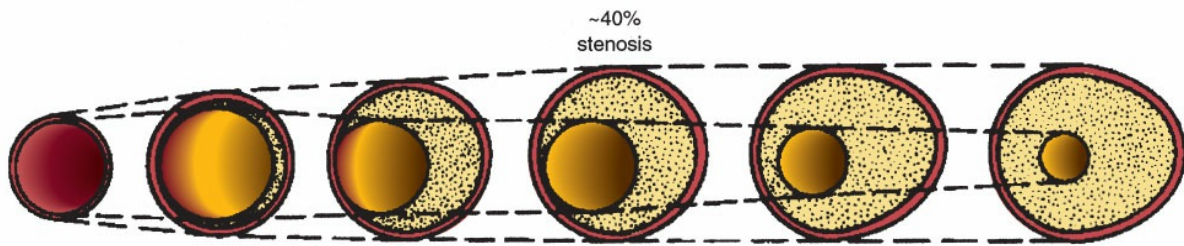

Figure 26-11 Proposed arterial adaptation to enlarging atherosclerotic plaques. Initially, the artery enlarges to maintain the luminal diameter despite the enlarging plaque. After the plaques create a stenosis of more than 40%, the artery can no longer adapt, and a luminal stenosis develops. (Reprinted with permission from Glagov S, Weisenberg E, Zarins CK, et al. Compensatory enlargement of human atherosclerotic coronary arteries. *N Engl J Med.* 1987;316:1371.)

Clinical Presentation

Ischemia of the lower extremity can progressively cause intermittent claudication, ischemic rest pain, skin ulceration, and gangrene. The degree of ischemia determines the presentation. Claudication, from the Latin *claudatio* (to limp), is characterized by reproducible pain in a major muscle group that is precipitated by exercise and relieved by rest. The joints and foot are spared because they have little muscle mass. The mechanism is straightforward; these patients maintain adequate arterial perfusion at rest, but their arterial occlusions prevent the augmentation of blood flow necessary to meet the metabolic demands of active muscles during exercise. The result is conversion to anaerobic metabolism and painful local metabolic acidosis. The muscle groups that are affected by claudication are always one level “downstream” from the level of arterial obstruction. Hence, aortoiliac occlusion classically causes Leriche syndrome, defined by impotence, lower-extremity claudication, and muscle wasting of the buttocks. Occlusion of the SFA causes calf, but not thigh, claudication because the thigh blood supply comes from the profunda femoris artery.

The natural history of untreated claudication is generally benign. In one landmark population study (Framingham), the risk of major amputation was only 5% within 5 years if claudication was treated conservatively. With cessation of cigarette smoking and an organized exercise program, as many as 50% of patients with claudication improved or completely resolved their symptoms. The most common cause of death in patients with claudication is the systemic manifestation of atherosclerosis, such as cardiac or cerebral events.

Ischemic rest pain indicates more advanced peripheral ischemia. Most commonly, patients have pain in the toes and metatarsal heads while lying down at night. Temporary relief is achieved by dangling the legs over the side of the bed or walking. By making the feet more dependent, gravitational hydrostatic pressure increases arterial pressure and temporarily enhances oxygen delivery. Rest pain is caused by nerve ischemia of tissues that are most sensitive to hypoxia. Nocturnal cramps in the calf muscle are unassociated with impairment of blood flow and can be distinguished from true rest pain by the location of the pain (calf vs. distal foot) and the absence of advanced ischemic changes in the skin.

Ulceration of the skin of the toes, heel, or dorsum of the foot can occur as a result of arterial insufficiency. Even minor trauma such as friction from an ill-fitting shoe, poor nail care, or a small break in the skin can lead to progressive ulceration in the setting of insufficient arterial flow. Ulcers caused by arterial insufficiency are usually painful, except in patients with diabetes who often have associated peripheral neuropathy. Ischemic

ulcers may have a punched-out appearance and a pale or necrotic base. By comparison, ulcerations caused by venous insufficiency usually occur at the level of the medial or lateral malleolus (“gaiter zone”).

Diabetic ulcerations are painless and are located on the plantar or lateral aspect of the foot, in areas of pressure. They are a direct result of the neuropathy of diabetes. Because of the injury to the autonomic, motor, and sensory nerves, the skin becomes dry and the foot can become deformed (Charcot’s foot) and insensate. The changes associated with diabetes are worsened by the arterial occlusive process that often accompanies diabetes.

The outlook for patients with rest pain or ulceration is far worse than that for patients with claudication. If untreated, nearly 50% of patients with rest pain come to amputation for intractable pain or gangrene within a short period. Dry and wet gangrene are differentiated clinically. Dry gangrene is mummification of the digits of the foot without associated purulent drainage or cellulitis. Wet gangrene is associated with ongoing infection. The severely ischemic foot is a nidus for the colonization and growth of bacteria and is generally malodorous with copious purulent drainage. The outlook is ominous with likely sepsis and immediate limb loss unless the necrotic tissue is removed and the limb is revascularized. The most common cause of a major limb amputation is diabetes, and a diabetic with a limb amputation has a 2-year survival rate of 50%.

Evaluation

Routine evaluation of patients with PAD includes a thorough physical examination and noninvasive vascular testing. A search for coexisting cardiovascular disease is mandatory. Inspection of the legs and feet may show loss of hair on the distal aspect of the leg, muscle atrophy, color changes in the leg, and ulcers or gangrene. Patients with severe PAD often have Buerger’s sign (dependent rubor). When the foot is dangled, pooling of oxygenated blood in the maximally dilated arteriolar bed distal to an arterial occlusion causes the foot to appear ruborous (red). When the extremity is elevated, hydrostatic pressure decreases, pooled blood drains, and the foot becomes white (pallor).

Intermittent claudication can be differentiated from musculoskeletal or neurogenic pain by a careful history, physical examination, and noninvasive vascular evaluation. Neurogenic lower-extremity pain is usually not located in major muscle groups and is rarely precipitated by exercise. Straight-leg raised lifts and findings of sensory examinations may be abnormal. Musculoskeletal pain is often present at rest. Pain secondary to spinal stenosis is relieved by bending forward while walking. It often radiates down the limb and is not relieved immediately by resting.

Physical examination should include investigation of the presence and character of the arterial pulse in the groin (femoral artery), in the popliteal fossa (popliteal artery), in the dorsum of the foot (dorsalis pedis artery), and posterior to the medial malleolus (posterior tibial artery). All pulses should be confirmed by Doppler ultrasound.

Patients with extremity ischemia should be examined with continuous-wave Doppler ultrasound (Figure 26-12). The Doppler probe emits 2- to 10-MHz ultrasonic waves that are reflected by flowing red blood cells and detected by a receiving crystal. The frequency shift between the transmitting and the receiving crystals is proportional to the velocity of the moving particles and provides a qualitative assessment of the degree of stenosis. Normally, a triphasic waveform is seen, representing the forward flow of systole, reversal of the arterial velocity waveform against the relatively high-resistance vascular bed, and resumption of forward flow

during diastole. If proximal stenosis is present, the pulse volume from cardiac contraction loses kinetic energy crossing the area of stenosis and does not have enough energy to recoil against the vascular outflow bed. As a result, the Doppler signal becomes biphasic. With further progression of proximal arterial stenosis, the waveform becomes widened and it eventually becomes monophasic (Figure 26-13).

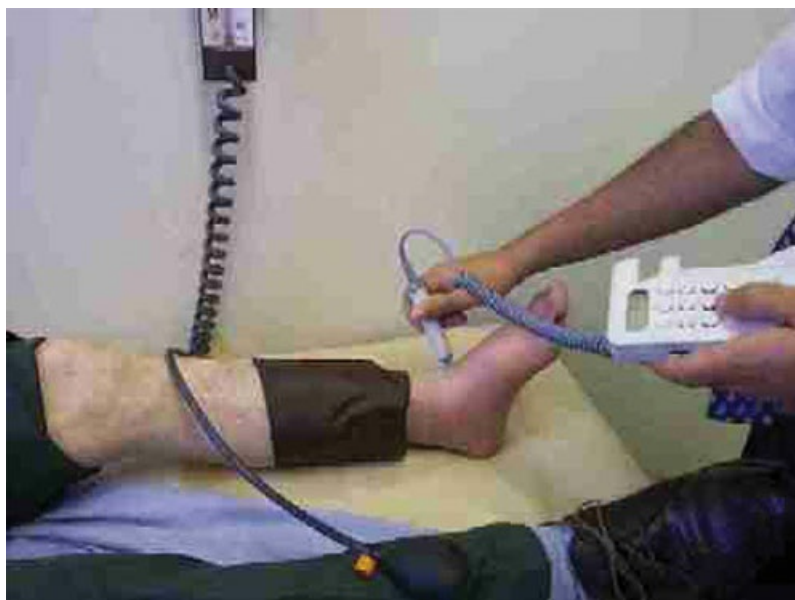

Figure 26-12 A continuous-wave handheld Doppler is an inexpensive instrument that can be used at the bedside to both grade the quality of arterial signals and measure ankle or arm arterial pressures.

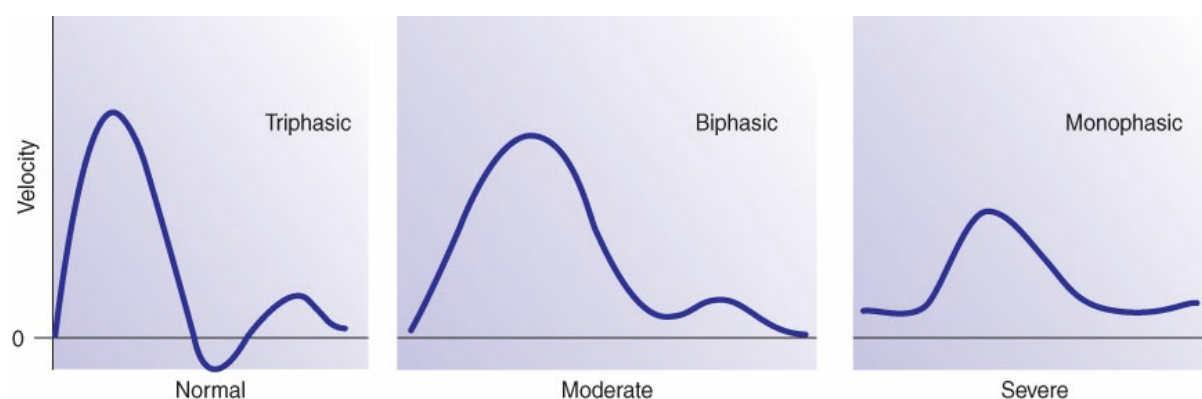

Figure 26-13 A Doppler ultrasound instrument provides an analog display of blood flow velocity (waveform). With progressive occlusion, the waveform changes from triphasic to biphasic to monophasic.

In addition to this qualitative assessment of disease, the systolic pressure within the arteries of the foot can be determined. A blood pressure cuff is inflated in the calf and then slowly deflated while the Doppler signal is monitored. The pressure at which a signal “reappears” is the systolic pressure within the artery. The pressure is normalized for all patients by dividing the ankle pressure by the systolic blood pressure in the arm and calculating the ankle-brachial index (ABI). In general, an ABI >0.9 is normal, an ABI <0.8 is consistent with claudication, and an ABI <0.4 is usually associated with rest pain or tissue loss. If the clinical assessment is confusing, patients should be observed while walking on a treadmill. The ABI of claudicators will drop when symptoms occur, whereas patients with other causes of leg pain will not show any change in pressure

measurements.

Advances in ultrasound technology have led to anatomic correlation using arterial duplex scanning. Duplex scanners provide two-dimensional visualization of blood flow within the artery and can also calculate the velocity of flowing blood. In regions of significant stenosis, high-velocity jets are seen as blood travels through the narrow lumen.

Diagnostic Imaging in Vascular Disorders

Patients with severe lifestyle-limiting claudication, rest pain, or gangrene should undergo diagnostic MRA or CTA. Contrast arteriography, performed with a percutaneous femoral artery puncture, is used when diagnosis is combined with a planned therapeutic procedure.

MR angiography and CTA do not require puncture of an artery and therefore do not have puncture site complications. In these studies, the dye is injected into a central vein, and timing of the images is critical to obtain quality studies. The risk of contrast complications still exists, though small. Gadolinium (MRA contrast agent) may rarely cause subcutaneous fibrosis in patients with renal failure, and most CTA contrast agents may exacerbate renal insufficiency. Newer techniques are being used for image capture that require much lower doses of contrast, and several new contrast agents are currently being used and evaluated in hopes of further reducing these complications.

Angiography involves puncture of a peripheral artery, with passage of an intravascular catheter for selective injection of arteries (Seldinger technique) (Figure 26-14). A needle and then a guide wire are percutaneously inserted into the femoral artery and advanced into the aorta under x-ray guidance. A catheter is then inserted over the wire into the aorta. After removal of the wire, a liquid contrast agent is injected into the catheter. This contrast mixes with the blood and is radiopaque. Wherever blood travels, so does the contrast, and regions of enlargement (aneurysms) or narrowing (stenosis) are visualized. When the catheter is removed, the puncture site is either compressed manually or closed with a permanent or absorbable mechanical device.

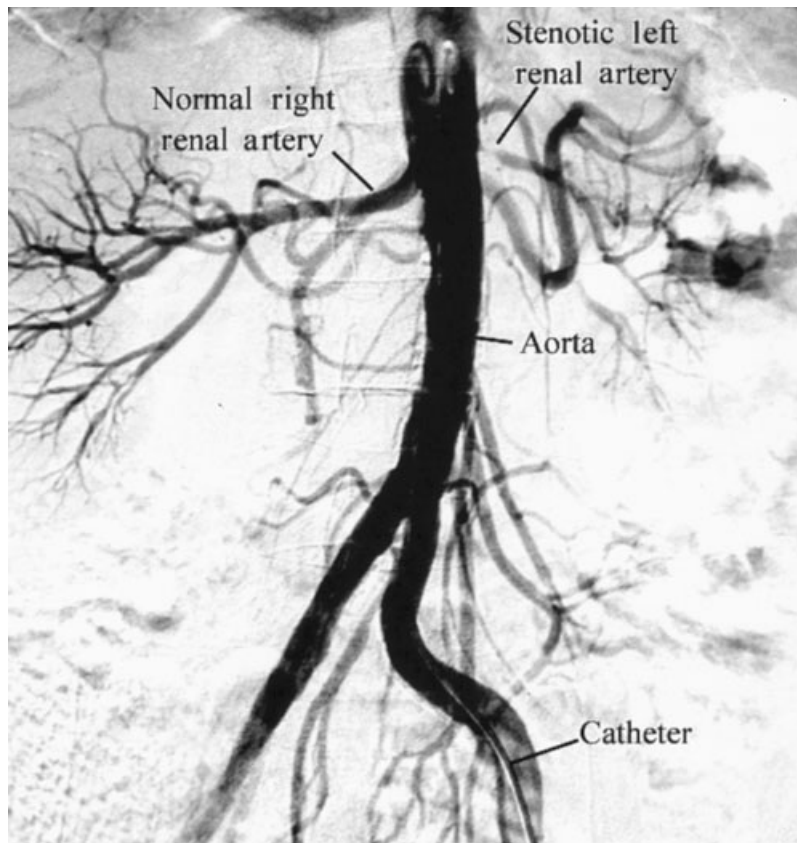

Figure 26-14 Example of an angiogram of the abdominal aorta. A proximal left renal artery stenosis is visualized.

The principal complications of angiography include bleeding or thrombosis at the puncture site caused by the insertion of the catheter, formation of a pseudoaneurysm at the puncture site, iatrogenic creation of an arteriovenous fistula, hypersensitivity reaction to the iodinated dye, and contrast-related renal toxicity. The latter complication is most common in diabetic patients. Bleeding may be immediate or delayed and may lead to a pseudoaneurysm later. The initial presentation of local bleeding often includes paresthesias in the involved limb because of compression of adjacent nerves. Thrombosis usually occurs within 6 hours of arterial puncture but may occur days later. Pseudoaneurysms secondary to catheter trauma may be thrombosed by duplex-directed compression, especially in patients who are not undergoing anticoagulation therapy. If compression therapy is not successful, then surgical exposure, with closure of the puncture site and repair of the injured intima, is appropriate.

In patients with known hypersensitivity to iodinated contrast material, steroids and antihistamines can be administered before the procedure to reduce the incidence and severity of reactions. All patients should be questioned carefully about previous allergic reactions before CT, MR, or catheter angiography or venography is performed. Hydration before and after angiography is important in all patients, but particularly in those with renal insufficiency.

Treatment of Peripheral Arterial Occlusive Disease

Medical Management

All patients with PAD require medical therapy. The leading cause of death for patients with PAD is MI;

proper risk factor modification is associated with decreased cardiovascular event rates. Medical therapy includes diet modification, exercise, tobacco cessation, antiplatelet therapy, heart rate and myocardial contractility control with the administration of a β -blocker, and treatment of hypertension, dyslipidemia, and diabetes mellitus. For patients with diabetes, a regular program of foot care (such as nail trimming, orthotic shoes, and shaving of calluses) helps prevent foot ulceration.

Endovascular Therapy

Since the first reported success of balloon dilation of coronary vessels in 1979, the technique of percutaneous transluminal angioplasty (PTA) has been used to treat short segment stenosis of peripheral arteries (Figure 26-15). PTA entails the passage of a small caliber wire through the region of stenosis or occlusion from a remote percutaneous puncture site. In the simplest of cases, a balloon catheter is then passed over the wire and inflated in the region of narrowing, thereby dilating the vessel and restoring its luminal diameter. This may be all that is needed, provided there is no significant dissection created at the site and no recoil of plaque resulting in residual stenosis. With recent advances in technology providing lower profile systems and longer length balloons, this approach has now been expanded to address more complex long-segment stenoses and even total occlusions. In addition, passage of the wire in between the layers of the wall, called “subintimal recanalization,” can be performed to create a new channel that can then be balloon-dilated to restore flow through the vessel without a surgical bypass. PTA can be complicated by acute vessel occlusion, usually the result of plaque rupture or intimal disruption and dissection, restenosis caused by elastic recoil, and vessel disruption. These events generally require stenting or, less commonly, need immediate surgical intervention.



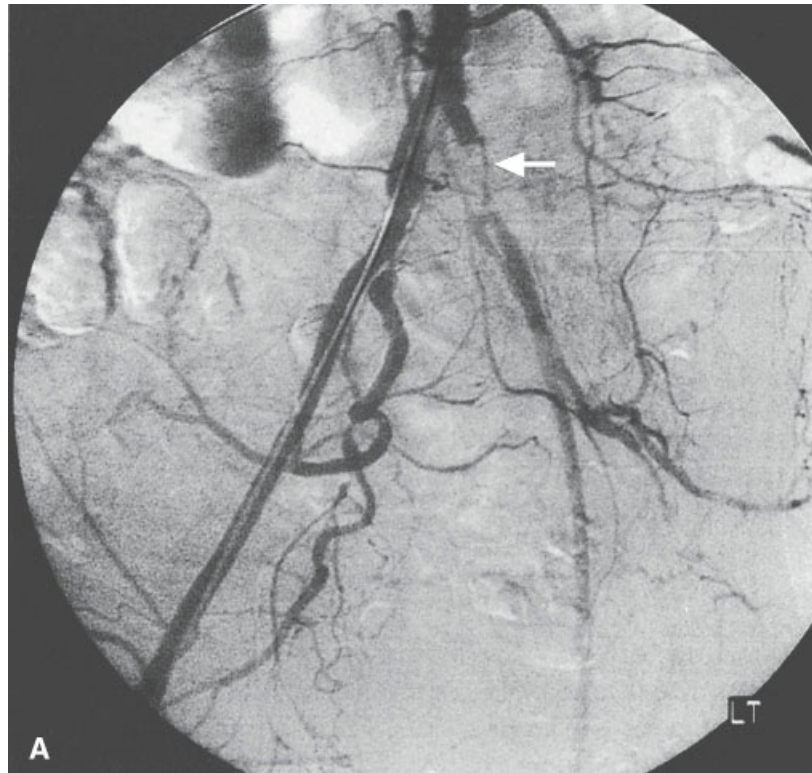

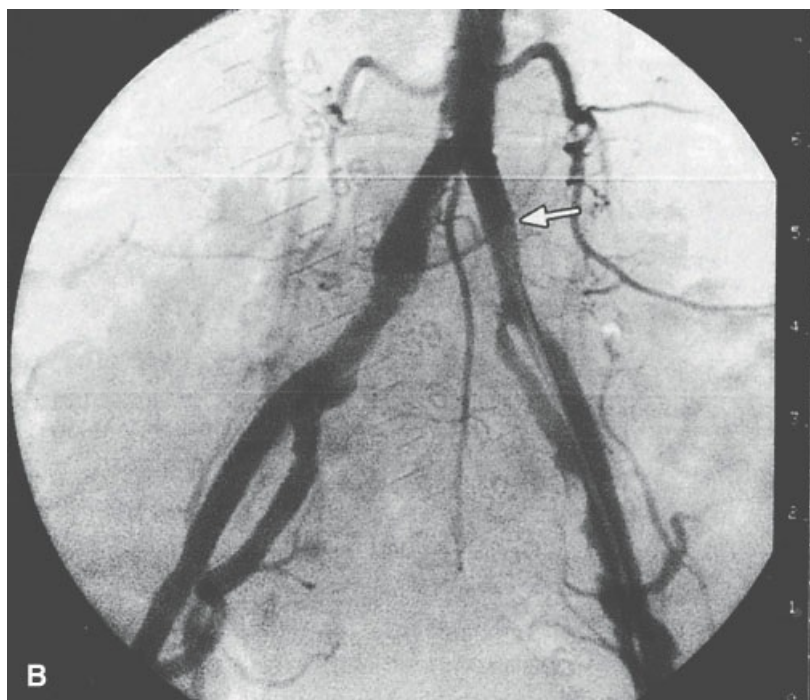

Figure 26-15 A, Angiogram showing a short segment occlusion of the proximal left common iliac artery (*arrow*). B, Successful percutaneous balloon angioplasty of the iliac lesion (*arrow*).

Several adjunctive techniques to PTA have improved the overall technical success of angioplasty by reducing the incidence of acute vessel occlusion. Balloon-expandable stainless steel stents, which create high radial force, are well suited for focal calcified lesions, which often occur at major vessel origins (common iliac, renal). Self-expanding nickel titanium (nitinol) stents offer more flexibility and range in diameter and length to accommodate lesions in long or tortuous arteries (external iliac, superficial femoral), but they provide less radial force. Most recently drug-eluting balloons and stents coated with antineoplastic, cytotoxic, or immunosuppressant drugs have been approved, and initial studies have shown promising patency results. All stents are at risk for fracture, so caution must be used in placing them in areas of high flexion such as hip or knee joints.

Atherectomy, or removal of the plaque, is an alternative to angioplasty or displacement of plaque (Figure 26-16). This debulking approach, using rotational or orbital blades or laser energy, is appealing because of its potential to reestablish maximal luminal area and limit or avoid foreign body application. Finally, covered stent grafts have begun to emerge with favorable results over uncovered bare metal stents, especially in regions of previous stent placement or when the arterial lumen has renarrowed after angioplasty.

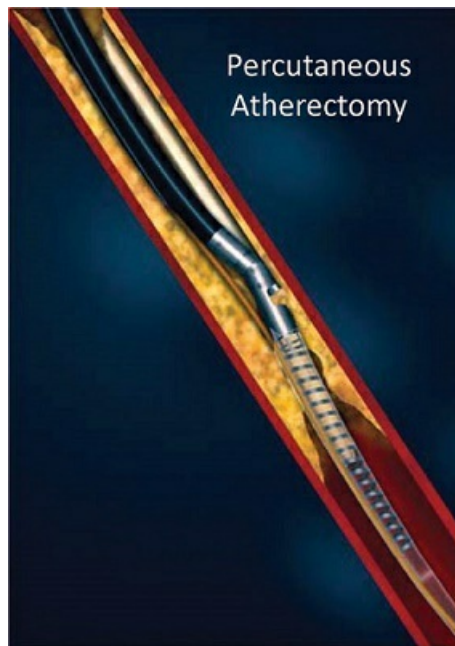

Figure 26-16 Atherectomy refers to the mechanical removal of plaque by debulking it, as opposed to compressing it against the arterial wall, which occurs with balloon angioplasty. However, atherectomy exposes the arterial flow surface to debris and has a high incidence of restenosis.

Irrespective of the approach used to open a stenotic or occluded limb artery, studies demonstrate the significant potential for failure because of restenosis. This complication of luminal diameter reduction from 6 months to 1 year postprocedure is best explained as a remodeling of the artery in reaction to the trauma of the initial intervention and the development of neointimal hyperplasia. This is a complex inflammatory mechanism involving cellular proliferation, monocytic invasion, and ultimately smooth muscle cell migration and collagen deposition. Neointimal hyperplasia continues to limit the long-term efficacy of minimally invasive interventions. Multiple approaches are being studied in an attempt to inhibit neointimal hyperplasia and reduce the incidence of restenosis. These include systemic anti-inflammatory regimens, continued development and evaluation of other drug-eluting stents, bioabsorbable stents, biologic adjuncts involving progenitor cells, phototherapy, and brachytherapy. These techniques are still being evaluated for safety and long-term success.

Iliac interventions, which usually involve stenting as well as angioplasty, demonstrate 70% to 90% primary patency at 1 year. This success has reduced the use of open aortofemoral reconstructions in favor of this less-invasive interventional approach.

In contrast, infrainguinal interventions still remain a therapeutic challenge. SFA stenoses or occlusions can typically be treated with high initial technical success rates. The mechanics and biology of this vessel remain poorly understood. Extreme flexion, extension, and torsion occur in the SFA just above-the-knee joint, which can lead to stent fracture. Even without stents, neointimal hyperplasia can occur anywhere along the vessel and lead to failure. Several approaches are utilized, including PTA/stenting, subintimal angioplasty, atherectomy, drug-eluting balloons and stents, and covered stent grafting. In recent studies, success rates of 80% at 1 year have been reported. However, in practice, no single approach has defined itself as being superior. These interventional approaches to SFA disease may be most applicable in severe claudicators in

whom bypass surgery may not be desirable because of other risk factors, and in patients with critical limb ischemia who have comorbidities. Overall, the incidence of interval restenosis and intervention failure is between 20% and 50% at 1 year. Antiplatelet agents are routinely used following any endovascular intervention to prevent acute thrombosis. Clopidogrel, along with aspirin, should be used for at least 6 weeks, followed by aspirin alone indefinitely.

The extent of atherosclerotic disease impacts the long-term results of endovascular procedures. Longer, more extensive arterial blockages have been shown to reduce the long-term patency. The Transatlantic Inter-Society Consensus (TASC) classification system attempts to classify arterial blockages and give guidelines for treatment options on the basis of lesion location, degree of stenosis, and lesion length.

Angioplasty of the infrapopliteal and tibial vessels is generally reserved for patients who are poor surgical risks or who have limited bypass conduit and only need to heal a limited foot ulcer. With improved available technology, 1-year patency rates have been shown to be 50% to 75% after 1 year.

Surgical Management of PAD

Endarterectomy (excision of the diseased arterial wall, including the endothelium, the occluding plaque, and a portion of the media) is the standard operative treatment for carotid bifurcation atherosclerosis, but endarterectomy has more limited usefulness in the treatment of lower-extremity occlusive diseases because lower-extremity atherosclerotic disease is often extensive with no discrete starting or ending points. Few patients with aortoiliac disease are candidates for aortoiliac endarterectomy, but many surgeons use local endarterectomy of the common femoral artery and profunda femoral arteries to improve outflow for an aortofemoral bypass graft or inflow for an infrainguinal bypass. Common femoral endarterectomy is becoming an increasingly important technique in combined approaches, when used with either iliac stenting or SFA atherectomy or stenting. This hybrid approach makes the overall procedure far less invasive.

Bypass procedures are the principal operative treatment for PAD. Aortoiliac occlusive disease may be treated with aortobifemoral bypass, although endovascular approaches are the current method of choice for most patients. When the aortic disease is extensive and the aorta is occluded and must be bypassed, using a combination of abdominal and groin incisions, a prosthetic graft is sutured to the infrarenal aorta and tunneled through the retroperitoneum to both femoral arteries (Figure 26-17). In patients with concomitant SFA occlusion, the profunda femoris artery is the primary outflow bed. Aortofemoral bypass grafting is a durable procedure with a 5-year patency rate of >90%. When aortofemoral bypass graft limb occlusion occurs, it is usually caused by the progression of distal outflow disease, which limits blood flow through the graft.

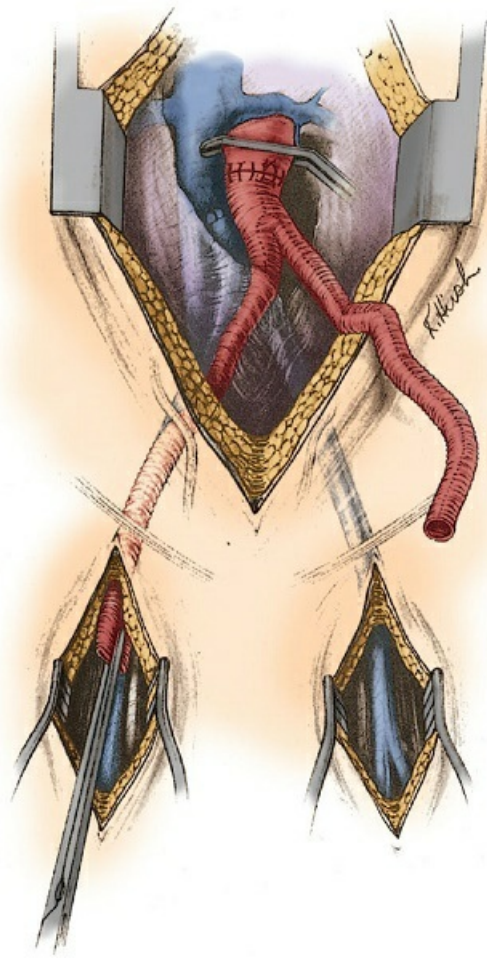

Figure 26-17 Aortobifemoral bypass graft showing the creation of the retroperitoneal tunnels to the groins. (Reprinted from Zarins CK, Gewertz BL. *Aneurysms*. In: Zarins CK, Gewertz BL, eds. *Atlas of Vascular Surgery*. 1st ed. New York, NY: Churchill Livingstone; 1989:51. Copyright © 1989 Elsevier. With permission.)

If the patient has an occluded aorta and is a prohibitive surgical risk for an intra-abdominal procedure or has had multiple intra-abdominal procedures or infections (“hostile” abdomen), extra-anatomic bypasses are considered. Extra-anatomic bypasses include axillary artery-to-femoral artery bypass grafts and femoral artery-to-femoral artery bypass grafts. These grafts typically use prosthetic conduits tunneled from one artery to the other in the subcutaneous tissue. In critically ill patients, this procedure may actually be performed with local anesthesia and intravenous (IV) sedation. The patency rates for extra-anatomic bypasses are lower than those for aortofemoral bypass grafts, but still acceptable. Occlusions typically occur because of neointimal hyperplasia at the anastomoses or because of progression of distal disease, but can also occur secondary to the longer length of the bypass graft and/or graft compression or kinking within the subcutaneous tunnels. Systemic anticoagulation is often used to improve patency.

In patients with ischemic rest pain and occluded superficial femoral arteries with proximal profunda femoral artery stenoses, opening the stenoses by profundaplasty, combined with femoral endarterectomy, can increase lower leg perfusion through collaterals and relieve most symptoms. However, if the ischemia has progressed to tissue loss or gangrene, it is unlikely that profundaplasty alone can adequately increase arterial

inflow into the leg to heal the ulcerative lesions. In this case, arterial bypass must be performed.

Patients who have infrainguinal occlusive disease can often be treated with bypass of the occluded segment. Bypass to the popliteal artery above the knee is performed with either the patient's own (autologous) vein or a prosthetic graft; both have comparable initial results. In contrast, prosthetic bypasses to arteries below-the-knee function more poorly. These distal bypass procedures are best accomplished with an autologous vein (Table 26-3). Saphenous vein bypass grafts are harvested and either reversed, so that the venous valves are in the same direction as that of arterial flow, or alternatively, *in situ* bypasses can be performed in which the saphenous vein is left in its normal anatomic position and the vein valves are disrupted with a valvulotome. This approach allows a better size match between the artery and the vein and can often be performed with minimal incisions. Disadvantages of *in situ* bypass include endothelial injury during passage of the valvulotome and the possibility of missing a valve cusp (retained valve).

TABLE 26-3 Outcomes of Infrainguinal Arterial Bypasses

Graft Type	2-y Patency (%) Primary/Secondary	4-y Patency (%) Primary/Secondary
Above-knee femoropopliteal, PTFE	75	60
Above-knee femoropopliteal, vein	80	70
Below-knee femoropopliteal, PTFE	60	40
Below-knee femoropopliteal, vein	75–80/90	70–75/80
Femoral-tibial bypass, PTFE	30	20
Femoral-tibial bypass, vein	70–75/80–90	60–70/75–80

PTFE, polytetrafluoroethylene.

In situations where an ipsilateral saphenous vein is not available, alternative conduit must be used. The contralateral saphenous may be used if available, but caution must be taken to consider the circulation in the other leg and the potential need for its own bypass. Upper extremity veins can also be a valuable source of conduit. Cephalic and basilic veins can often be harvested and combined to create a composite or “spliced” graft long enough to accomplish a leg bypass. If no adequate venous conduit is available, prosthetic bypass to the tibial level can still be used. Outcomes can be improved with the use of a vein patch or cuff at the distal anastomosis in an effort to improve the hemodynamics of this critical connection. In instances of toe or foot gangrene and no available autologous conduit, “cryovein” (cryopreserved human vascular allografts or cadaver vein) or human umbilical vein can be used as alternative conduits. Patency rates are much poorer than with autologous vein, but they can remain patent long enough to heal an ulcer or amputation wound. Bypass grafts to the vessels in the foot are now routinely used for limb salvage.

Postoperative duplex ultrasound surveillance of vein bypass grafts is useful in identifying anastomotic and midgraft stenoses that, if uncorrected, could lead to graft failure. The combination of duplex graft surveillance and either balloon angioplasty or surgical repair of stenotic lesions results in higher long-term patency of the saphenous vein bypass graft. The “assisted” patency rates of these vein grafts approach 90% at 2 years post bypass. In contrast, if a stenosis of a saphenous vein graft is allowed to progress to occlusion before it is

revised, the patency rate at 2 years is only 30%.

Immediate complications of arterial bypass graft procedures include postoperative bleeding from the anastomotic sites, graft thrombosis, wound infection, and lymphatic leakage that results in a lymphocele (lymphatic fluid collection). Because many patients with peripheral arterial occlusive disease have concomitant coronary artery disease, renal insufficiency, or pulmonary obstructive disease, other serious postoperative cardiopulmonary complications are always a concern in the postoperative period.

In summary, lower-extremity revascularization must be individualized to each patient. Claudication can be adequately treated by risk factor modification, especially smoking cessation and structured exercise. Interventions in this setting should be justified by advanced, debilitating symptoms that restrict daily activities or threaten an individual's livelihood. A percutaneous approach for intervention using any of the techniques described may be the most appropriate first line of treatment in this setting, reserving more invasive approaches for more advanced disease. For limb-threatening disease such as rest pain, tissue loss, or gangrene, a bypass is often the best option. Interventional techniques in this setting should be used for patients with high surgical risk. In either case, the best long-term results require the appropriate use of antiplatelet or anticoagulant therapy, ideal medical management of other risk factors, and vigilant surveillance with reintervention if needed.

Amputation may be the only option in some patients with severe rest pain or gangrene who are not candidates for revascularization. In general, the more distal the amputation is, the better the rehabilitation potential is. Distal amputations include toe, transmetatarsal, and Syme's (ankle) amputations. If arterial inflow is inadequate and an arterial bypass cannot be performed, then a BKA or above-the-knee (AKA) amputation may be required.

It is important to choose the appropriate site for amputation to ensure adequate wound healing. A BKA is often the lowest level that will heal; it is important to attempt to preserve the knee joint, because significantly more energy is required to ambulate with an AKA prosthesis.

AKA is required when profound ischemia and gangrene extend to the knee. At this higher amputation level, healing is likely, even in advanced ischemia. AKA amputation is also indicated in patients who are bedridden or represent a high surgical risk because of other medical conditions.

Chronic Intestinal Ischemia

The visceral arterial supply includes the celiac axis, superior mesenteric artery (SMA), and inferior mesenteric artery. If one of these visceral vessels becomes stenotic or occluded, the other two vessels, through the gastroduodenal artery and marginal artery, can supply significant collateral flow (Figure 26-18). If the gastroduodenal artery is not well developed or there is occlusion of two of the three major arterial pathways to the visceral organs, patients may experience visceral ischemic symptoms. Once two vessels are occluded, symptoms become very common.

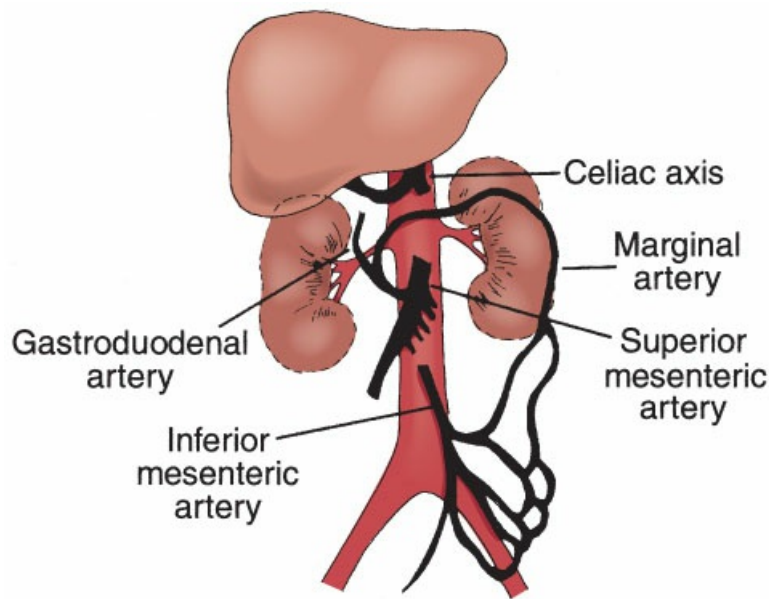

Figure 26-18 The intestinal circulation is characterized by three main vessels: the celiac axis, superior mesenteric artery, and inferior mesenteric artery. Collaterals connect these vessels so that chronic occlusion of one vessel is well compensated.

Clinical Manifestations and Diagnosis

The clinical manifestations of chronic intestinal ischemia include postprandial abdominal pain and weight loss. Postprandial pain usually occurs within an hour after meals and ranges from a persistent epigastric ache to severe, disabling, cramping pain. Many patients have a fear of food because of the intimidation of postprandial pain and limit their oral intake. This factor accounts for the significant weight loss seen in many patients. The malnutrition associated with chronic visceral ischemia can be severe and is frequently mistaken for carcinomatosis or primary visceral malignancies. Associated symptoms of systemic atherosclerotic disease are often present (e.g., coronary artery disease, claudication, CVA).

The diagnosis is based on an accurate history and physical examination as well as duplex ultrasound studies, CTA, and mesenteric angiography of the visceral vessels. Noninvasive duplex scans assess the flow within the visceral vessels as well as the presence of a proximal arterial stenosis. The limitation of the duplex scan is its inability to evaluate the visceral vessels if a significant amount of bowel gas is present or if there is significant calcification in the visceral vessels. Therefore, CT or MR angiograms are the best diagnostic study. They are used to show hemodynamically significant lesions of at least two of the three major visceral vessels and evidence of collateral flow circumventing the stenotic mesenteric vessel. Catheter angiograms are used for interventions.

Treatment

Mesenteric revascularization usually provides symptomatic improvement and prevents catastrophic mesenteric infarction. Mesenteric revascularization should be considered in patients who have symptoms consistent with mesenteric ischemia as well as angiographic evidence of significant visceral occlusive disease.

Proximal mesenteric artery balloon angioplasty and stenting is being used much more frequently in the treatment of chronic mesenteric ischemia, for both thrombotic occlusions and preocclusive stenoses. Although

the long-term durability of angioplasty/stenting is not quite as good as surgical bypass (approximately 70% PTA vs. 90% surgical over 3 years), the immediate morbidity is much less, favoring the use of these techniques in older and nutritionally depleted patients.

Surgical revascularization options include endarterectomy of the proximal visceral vessels or bypass with synthetic grafts. An autogenous vein is used only when infection is a significant risk. Many experienced surgeons routinely revascularize at least two of the visceral vessels to maximize the durability of the repair. Bypass routes are either retrograde or antegrade bypass to the SMA and celiac axis. The antegrade bypass from the supraceliac aorta is preferable because of the direct course of the bypass graft and a reduced risk of kinking, but this procedure is more stressful because of the need to temporarily occlude the aorta above the celiac artery. Retrograde bypasses can originate from either the infrarenal aorta or an iliac artery but are more prone to kink when the mesentery is returned to its normal position.

Renovascular Hypertension

Renovascular hypertension accounts for approximately 5% of the causes of hypertension, but this disease is responsible for a disproportionately high proportion of cases of curable hypertension, especially in children and young adults. Atherosclerosis is the most common cause of renal artery stenosis, but it occurs in older patients. Fibromuscular dysplasia and posttraumatic dissections are less common causes but are, in fact, more amenable to treatment. Although most patients with renal artery stenoses are asymptomatic, these obstructive lesions may be associated with poorly controlled blood pressure (renovascular hypertension) or renal insufficiency (ischemic nephropathy). Other causes of surgically correctable hypertension include pheochromocytoma, aldosterone-secreting tumors, and descending thoracic aortic coarctation.

Atherosclerotic renal artery lesions usually occur in the proximal portion of the renal artery and often represent an extension of an aortic plaque into the renal artery ostium. In contrast, fibromuscular dysplasia most commonly involves the middle to distal portion of the renal artery, with sparing of the proximal aspect of the renal artery (Figure 26-19). Fibromuscular dysplasia is a hyperplastic, fibrosing process of the intima, media, or adventitia. It occurs in children (equal sex distribution) or in the second to fourth decade (more common in women). Bilateral involvement is seen in as many as 50% of cases.

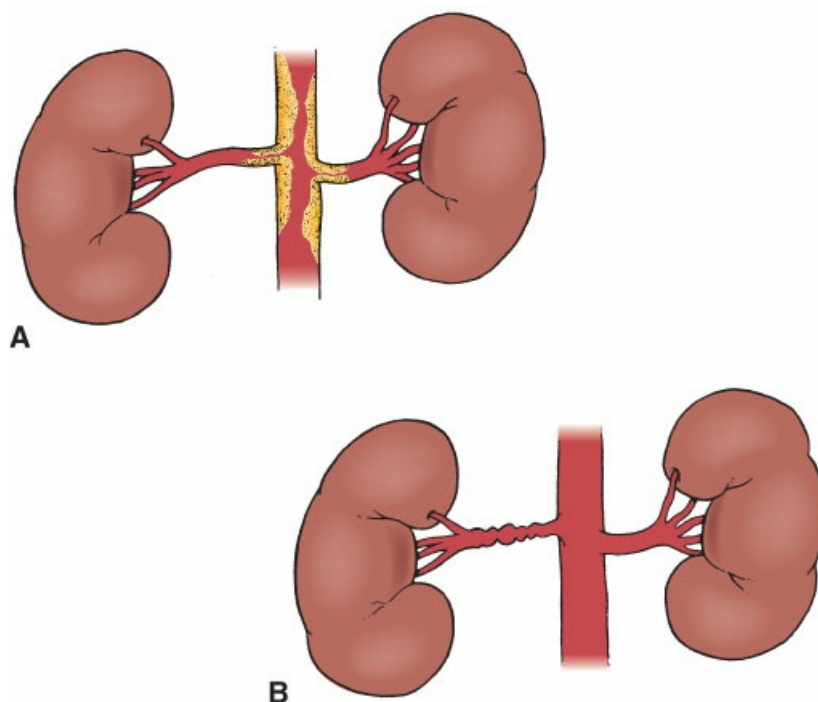

Figure 26-19 A, Stenotic lesions of the renal artery cause hypoperfusion of the kidney and activation of the renin–angiotensin system. As a result, significant hypertension occurs. Atherosclerotic lesions usually involve the origin to the middle portion of the renal artery. B, Fibromuscular hyperplasia involves the middle to the distal portion of the renal artery.

Critical stenosis of the renal artery causes decreased blood pressure and flow to the kidney as well as decreased glomerular filtration. This change stimulates the renal juxtaglomerular apparatus to produce renin, which catalyzes the conversion of angiotensinogen to angiotensin I. Angiotensin-converting enzyme then converts angiotensin I to angiotensin II, a potent vasoconstrictor. Angiotensin II also stimulates the production of aldosterone, causing sodium retention and increased plasma volume. This combination of vasoconstriction and sodium retention causes a hypertensive state. With the progression of bilateral renal artery stenoses, patients may have inadequate blood flow to support renal function and may develop ischemic nephropathy.

Most untreated patients have profound diastolic hypertension, with diastolic pressures occasionally exceeding 120 mm Hg. An epigastric or flank bruit may be noted on auscultation of the abdomen and suggests turbulent flow within the renal artery.

Diagnosis

Renal artery stenosis should be suspected with the onset of hypertension in patients younger than 35, worsening of previously well-controlled blood pressure, uncontrolled hypertension despite three or more antihypertensive medications, flash pulmonary edema, or severe hypertension with a rapid decline in renal function. For patients with suspected renal artery stenosis, screening studies include renal duplex scan, renal function studies, and CT or MR angiography.

Renal duplex ultrasonography can assess the flow velocity profile in both renal arteries and the juxtarenal aorta. A significant difference in renal artery velocities (renal artery–to–aorta ratio >3.5) suggests the presence

of a hemodynamically significant renal artery stenosis. The duplex scan can also determine renal parenchymal size and assess whether one of the kidneys is atrophying as a result of ischemia. With an experienced technologist, the sensitivity and specificity of renal artery duplex ultrasonography for detecting significant renal artery stenosis is >90%.

A functional test for renovascular hypertension is the captopril challenge test. Captopril, an angiotensin II-converting enzyme inhibitor, prevents the conversion of angiotensin I to angiotensin II. Because of the blockage of synthesis of angiotensin II, more renin is produced and plasma renin levels are elevated after captopril administration. A positive captopril test also leads to a decrease in the glomerular filtration rate because of the blockage of the effect of angiotensin II on the efferent arteriole of the renal glomeruli. Without the vasoconstriction of the efferent renal arteriolar bed, there is decreased outflow resistance and less of a pressure gradient to allow for renal filtration.

CT or MR angiography can reliably detect renal artery stenosis. Unfortunately, CT scan is associated with the use of potentially nephrotoxic IV contrast agents that can worsen renal function, and MR angiography does not identify calcium and may overestimate the severity of stenosis. Also, these studies are expensive for use as screening tools. Catheter renal arteriography not only detects renal artery stenoses but also assists in determining kidney size by evaluating the postinjection nephrogram. At the time of renal angiography, a pressure gradient can be measured using a pressure sensing wire or a small catheter that is attached to a pressure monitor and withdrawn across the region of suspected stenosis. A pressure gradient greater than 10 mm Hg is consistent with a significant renal artery stenosis.

Treatment

In young patients with fibromuscular dysplasia, antihypertensive medications are often ineffective in controlling severe renovascular hypertension. For example, angiotensin II-converting enzyme inhibitors, usually very effective drugs for hypertension, should be avoided in cases of bilateral renal artery stenoses because these drugs decrease glomerular filtration by altering postglomerular capillary tone. In the worst circumstances, they may cause acute renal failure.

In patients with severe hypertension and hemodynamically significant renal artery stenoses, renal revascularization should be considered. Fibromuscular dysplasia responds exceptionally well to percutaneous transluminal balloon angioplasty without stenting in all age groups. Current experience with fibromuscular disease in pediatric patients and young adults suggests that more than 95% of patients are cured or significantly improved with renal artery angioplasty. Atherosclerotic lesions of the proximal renal artery are most frequently treated with both angioplasty and stenting, because angioplasty alone is associated with a high rate of restenosis. Unfortunately, few patients are cured of their hypertension after angioplasty/stenting for atherosclerotic renal artery stenosis, although a significant portion may have improved blood pressure control. The procedure may be complicated by worsening renal function from contrast nephrotoxicity or atheroembolism. Many vascular specialists recommend angioplasty/stenting as the initial method of treatment for renal artery stenosis. Open surgical bypass is reserved for those patients who fail endovascular intervention. A recent study comparing revascularization to medical therapy suggested limiting revascularization to a very selective group of patients.

Surgical treatment for renal vascular hypertension is performed in patients who have recurrent stenosis

after angioplasty. It is also performed when lesions are not correctable with angioplasty. Surgical interventions include endarterectomy of the atherosclerotic lesions and bypass to the renal artery from the aorta, iliac, hepatic, or splenic arteries.

Acute Arterial Occlusion

Acute occlusion of an extremity or visceral vessel can cause limb, intestinal, or life-threatening ischemia. Etiologies of acute arterial occlusion include *in situ* thrombosis of preexisting atherosclerotic occlusive disease, arterial emboli from another site, penetrating and blunt trauma, and thrombosis of a preexisting arterial aneurysm. Patients with preexisting arterial occlusive disease may have a history of claudication or intestinal angina before arterial thrombosis occurs. These patients may already have a well-developed collateral bed and may therefore develop less acute symptoms. In contrast, patients with arterial emboli, vascular trauma, or thrombosis of a preexisting aneurysm are usually asymptomatic before the arterial occlusion occurs and may have more profound ischemic symptoms.

Clinical Manifestations and Diagnosis

The classic presentation of limb-threatening acute arterial occlusion includes the “six Ps”: *pallor*, *pain*, *paresthesia*, *paralysis*, *pulselessness*, and *poikilothermia* (change in temperature). These changes are limited to the area distal to the region of acute arterial occlusion. For example, with femoral artery occlusion, the ischemic changes occur in the distal thigh, calf, or foot.

The great majority (80%) of arterial emboli originate in the left side of the heart. Thrombi form in the left atrium in patients with atrial fibrillation and in hypokinetic regions of previous MI. These thrombi can dislodge and embolize to the peripheral circulation. Nonthrombotic emboli can also occur from detached fragments of atherosclerotic lesions of the aorta and aortic valve. Mural thrombi within thoracic, abdominal aortic, and popliteal aneurysms can also cause distal embolization. The most common site of embolic occlusion is the femoral artery. Other common sites are the axillary, popliteal, and iliac arteries, the aortic bifurcation, and the mesenteric vessels.

Acute mesenteric ischemia results from arterial occlusion (embolus or thrombosis), mesenteric venous occlusion, or nonocclusive mesenteric ischemia (especially vasospasm). Embolization to the SMA accounts for approximately 50% of all cases of acute mesenteric ischemia; 25% of cases occur secondary to the thrombosis of a preexisting atherosclerotic lesion. Most emboli to the SMA lodge just distal to the origin of the middle colic artery, approximately 5 to 10 cm from the origin of the SMA (Figure 26-20). Nonocclusive mesenteric ischemia accounts for an additional 25% of cases of acute mesenteric ischemia. The etiology of nonocclusive mesenteric ischemia is multifactorial but usually involves moderate to severe mesenteric atherosclerotic lesions in association with a low cardiac output state or the administration of vasoconstricting medications, such as digitalis.

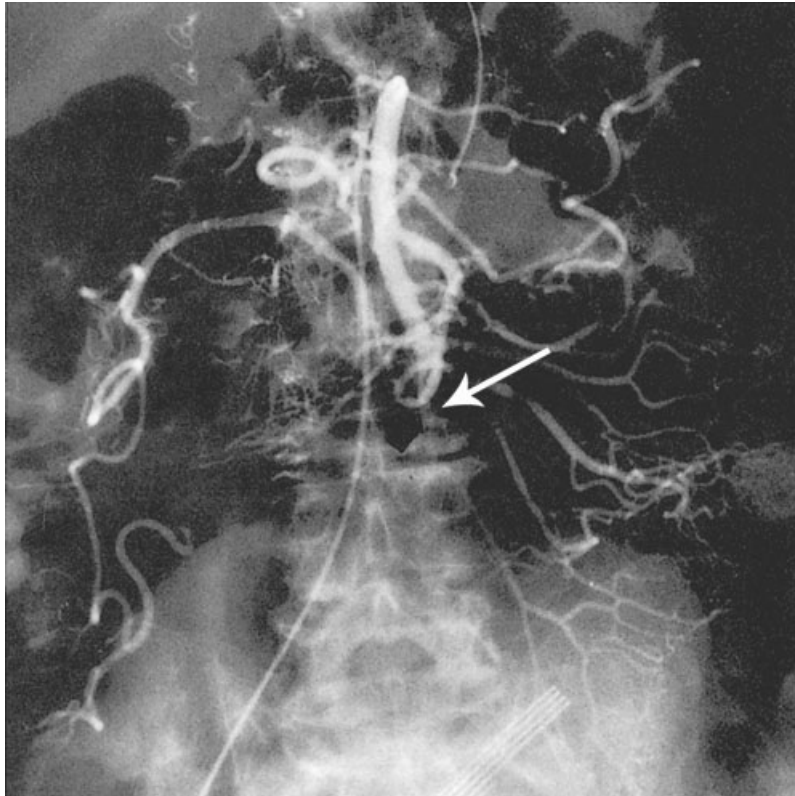

Figure 26-20 Acute embolus of the proximal superior mesenteric artery (*arrow*)

Acute mesenteric venous occlusion usually involves the superior mesenteric vein and its branches. It is an infrequent but life-threatening condition generally in patients with portal hypertension or hypercoagulability, and in elderly patients with a history of poor oral intake and dehydration. It presents as acute abdominal pain, with early lab values pointing toward intestinal ischemia. Diagnosis is aided by CT scan with IV contrast, which shows the thrombus within the mesenteric veins, as well as thickened bowel wall.

Treatment

Treatment of acute mesenteric venous thrombosis is anticoagulation; prompt surgery with venous thrombectomy is performed only for an acute abdomen; if the bowel is viable, continued systemic anticoagulation with heparin and a second-look surgery within 24 hours to assess bowel viability is recommended.

Irrespective of the arterial bed involved, patients with acute arterial occlusion require rapid evaluation and diagnosis to prevent limb-, bowel-, or life-threatening ischemia. Anticoagulation with IV heparin is administered to prevent further propagation of the thrombus, but heparin does not lyse existing clots. Contraindications to anticoagulation include a history of GI bleeding, a new neurologic deficit, head injury, ongoing sites of active bleeding, and antibodies to heparin. Aggressive fluid resuscitation and correction of ongoing systemic acidosis should be performed. Patients who are in critical condition may require inotropic cardiac support. Interventions should not be significantly delayed to allow for correction of the acidosis because the ongoing ischemia is usually the primary contributor to the acid-base disturbance.

In cases of limb-threatening ischemia, immediate surgical thrombectomy or embolectomy is performed. Preoperative arteriography may be of benefit in patients who have a history of arterial occlusive disease to

determine the sites of potential bypass. In contrast, in previously normal patients with sudden acute ischemia, arteriograms should be avoided and immediate surgical revascularization performed, with the exploration based on the level at which pulses are absent. More recently, some have advocated thrombolysis as first-line therapy.

The surgical approach is directed toward rapidly reperfusing the threatened extremity or organ. Reperfusion can be accomplished by embolectomy, endarterectomy, or surgical bypass. The results of revascularization are variable and depend on the extent of the occlusive disease and the duration of ischemia. In embolic occlusion, embolectomy is performed through peripheral vessels with specialized balloon-tipped catheters. Complete thrombectomy is performed both proximally and distally. Distal thrombectomy is essential because nearly one-third of patients with arterial occlusions have additional thrombus past the point of occlusion. Pathologic evaluation should be performed of all emboli, especially in the absence of atrial fibrillation, to ensure that the embolus is not of malignant origin.

After extremity or organ revascularization, the reperfused organ is examined to determine the extent of tissue damage and the potential for edema. If there is lengthy extremity ischemia (>4–6 hours), fasciotomy is often required to decompress the muscular compartments and prevent compression of the arteries, nerves, and veins (i.e., compartment syndrome).

Unfortunately, the mortality rate from acute arterial occlusion is relatively high. This high rate is related to the advanced age of the patient population as well as to comorbid factors such as severe myocardial disease. In the case of embolic arterial occlusion, postoperative long-term anticoagulation must be considered because one-third of patients have recurrent emboli within 30 days if not anticoagulated.

In patients who have acute arterial occlusion but present prior to profound ischemia, thrombolytic therapy has become first-line treatment if possible. The goal of thrombolysis is to reperfuse the limb or organ gradually, causing fewer systemic effects. It also spares the patient a surgical procedure with the attendant complications. This approach requires an arterial cannulation of the area proximal to the area of occlusion and the administration of a thrombolytic agent such as tPA. If therapy is unsuccessful or if there are signs of progressive critical ischemia, thrombolytic therapy is aborted and surgical revascularization is performed.

In any acute arterial occlusion involving the extremities, systemic ischemia-reperfusion syndrome may be expected. It is characterized by compartment syndrome, hyperkalemia, metabolic acidosis, myoglobinuria, and renal and pulmonary insufficiency. Vigorous hydration, alkalinization of the urine by IV route, and fascial decompression are all-important treatments in this setting.

Cerebrovascular Insufficiency

Arterial cerebrovascular insufficiency can result from occlusive, ulcerative, or aneurysmal disease of the carotid or vertebral arteries. The most devastating complication of cerebrovascular insufficiency is stroke. Stroke is the fifth leading cause of death in North America and the leading cause of long-term disability. Every year, more than 795,000 new strokes and 129,000 stroke-related deaths occur. The medical cost of managing patients after stroke is estimated at \$ 40 billion per year.

Strokes are caused by infarction or hemorrhage within the cerebral hemispheres. Approximately one-third of strokes are caused by embolism from atherosclerotic plaques in the carotid arteries of the neck. Although medical management, including antihypertensive, hypocholesterolemic, and antiplatelet agents, may help

prevent carotid atheroembolism, the most effective strategy is either removal of the plaque through carotid endarterectomy (CEA) or carotid stenting.

Blood reaches the brain through the paired carotid and vertebral arteries (Figure 26-21). The right and left carotid arteries originate from the innominate artery and the aortic arch, respectively. The vertebral arteries arise from the proximal portions of the subclavian arteries. The common carotid arteries in the neck bifurcate into the external carotid arteries (which supply the muscles of the face) and the internal carotid arteries. The internal carotid arteries have no branches in the neck, but they enter the petrous portion of the skull and give rise to the ophthalmic artery of the eye and the anterior and middle cerebral arteries that serve the cerebral cortex. The paired vertebral arteries form a single blood vessel within the brainstem (basilar artery) and then give rise to the posterior cerebral arteries and the arteries of the cerebellum. The arteries of the anterior and posterior circulation are part of a rich collateral network of vessels (circle of Willis) that is composed of the P1 segments of the posterior cerebral arteries, the posterior communicating arteries, the A1 segments of the anterior cerebral arteries, and the anterior communicating artery. Theoretically, an intact circle of Willis allows cerebral perfusion to be maintained in the face of occlusion or stenosis of one or more of the main branches. Unfortunately, this collateral network is complete in <25% of people.

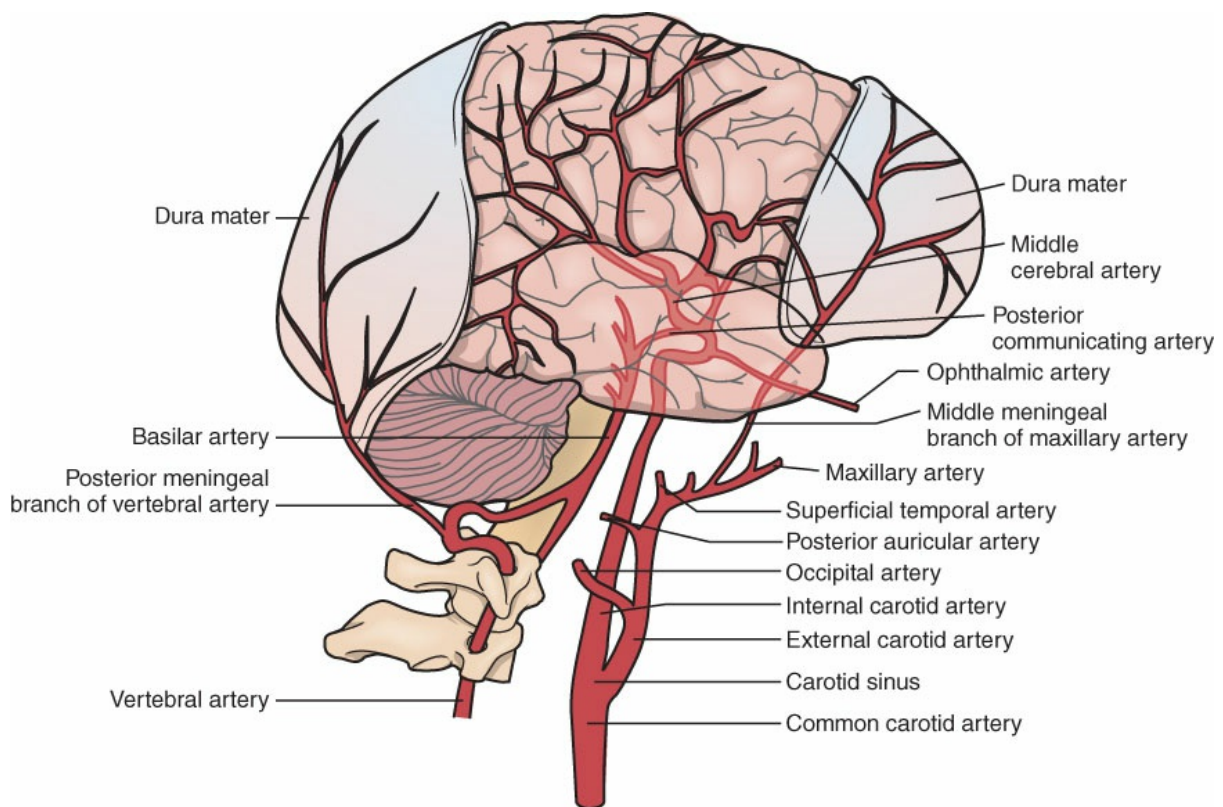

Figure 26-21 The cerebrovascular anatomy has multiple interconnecting arteries, although the circle of Willis is complete in only 25% of patients. Occlusion of one vessel may not lead to cerebral ischemia if the other vessels are patent.

Approximately 15% of the cardiac output is directed to maintain cerebral perfusion. The resting total cerebral blood flow is 100 mL/minute/100 g brain matter, with as much as 50 to 60 mL/minute/100 g directed to the more cellular gray matter and 20 mL/minute/100 g to the less cellular white matter. Cerebral

ischemia can result once the total perfusion is <18 mL/minute/100 g brain matter. Cerebral infarction can occur after the cerebral perfusion decreases to <8 mL/minute/100 g.

A number of mechanisms maintain cerebral blood flow in the face of systemic hypotension or fixed lesions in the carotid and vertebral arteries and intracerebral branches. Baroreceptors located at the carotid sinus sample and regulate blood pressure and heart rate. Further, cerebral vessels dilate in response to decreased perfusion pressure (autoregulation). This change is probably mediated by local receptors in the vascular smooth muscle and by autoregulatory autacoids (e.g., nitric oxide).

Although cerebral ischemia occasionally results from systemically induced decreased blood flow, atheroembolism is by far the most common cause of cerebral infarction. Cerebral embolism may originate from any source between the left atrium and cerebral arteries, including the atrial appendage, left ventricle, aortic valve, aortic arch, carotid bifurcation, carotid siphon, or small vessel intracranial disease. The most common source of emboli is an atherosclerotic lesion at the carotid bifurcation. Experimental models show that the carotid bifurcation contains areas of low and oscillatory shear stress. This finding may account for the transfer of circulating lipids to predisposed segments of the carotid bifurcation and the development of occlusive plaques. Like any lesion in the body, most plaques are eventually covered with a fibrous cap, or scar, and separated from the circulation. Occasionally, however, the fibrous cap is disrupted, allowing embolism of exposed plaque elements or laminated thrombus. Less common causes of carotid arterial occlusive disease include fibromuscular dysplasia, Takayasu arteritis, arterial dissection, and trauma.

Hypoperfusion can cause neurologic deficits in the watershed areas between the perfused territories of the main cerebral arteries, where collateral flow is marginal. Sudden thrombosis of the carotid artery can cause massive cerebral infarction or may be asymptomatic if there is adequate collateral circulation from the contralateral carotid artery and the basilar artery (silent occlusion).

Clinical Presentation

Symptoms of cerebral vascular insufficiency are classified according to the location of the deficit, its duration, and the presence of cerebral infarction. These symptoms can be either transient or permanent. Amaurosis fugax (fleeting blindness) is a transient monocular blindness that is caused by emboli to the ophthalmic artery. Classically, amaurosis fugax is described as a curtain of blindness being pulled down from superior to inferior and involving the eye ipsilateral to the carotid lesion. TIAs are short-lived, with often repetitive changes in mentation, vision, or sensorimotor function that are completely reversed within 24 hours. Most TIAs last only a few minutes before they resolve completely. Because TIAs often involve the middle cerebral artery distribution, patients often have contralateral arm, leg, and facial weakness. A stroke-in-evolution is a rapid progressive worsening of a neurologic deficit. A cerebral infarction, or CVA, is a permanent neurologic deficit, or stroke. Cerebral CT scan or MRI of a patient who had a stroke shows a region of nonviable cerebral tissue. MRI diffuse weighted imaging is generally the most sensitive in detecting cerebral infarction. Atherosclerotic carotid artery disease is not the only etiology of these clinical presentations. TIAs are also caused by migraines, seizure disorders, brain tumors, intracranial aneurysms, and arteriovenous malformations (AVMs).

The severity of the neurologic deficit is determined by the volume and location of the ischemic area of the brain. The most commonly involved area is the perfused territory of the middle cerebral artery (parietal lobe),

which is the main outflow vessel of the carotid artery. Hypoperfusion of the middle cerebral artery causes contralateral hemiparesis or hemiplegia and, occasionally, paralysis of the contralateral lower part of the face (central seventh nerve paralysis). Difficulty with speech (aphasia) is noted if the dominant hemisphere is involved. The left hemisphere is dominant in nearly all right-handed people and most left-handed people.

Patients with ischemia of the brain tissue that is supplied by the anterior cerebral artery have contralateral monoplegia that is usually more severe in the lower extremity. Posterior cerebral artery ischemia is usually related to the obstruction of both vertebral arteries or the basilar artery. Dizziness or syncope may be accompanied by visual field defects, palsy of the ipsilateral third cranial nerve, and contralateral sensory losses.

As with most syndromes of vascular insufficiency, the diagnosis is usually suggested by the history alone. A carefully elicited history may also localize the neuroanatomic deficit and the offending arterial lesion. Physical examination should include a thorough neurologic examination as well as a search for evidence of arterial occlusive disease in other vascular beds. The classic finding in a patient with carotid stenosis is a cervical bruit (high-frequency systolic murmur) heard during auscultation with a stethoscope placed at the angle of the jaw. Unfortunately, there is little correlation between the degree of stenosis and the pitch, duration, or intensity of the bruit. A minimal stenosis can produce a loud bruit, but a near-total occlusion may not produce a bruit at all. A bruit can also be produced from other cervical blood vessels or transmitted from the aortic valve. Because of the close proximity of the carotid artery to the ear, some patients actually note a buzzing or heartbeat in their ear referred from the carotid stenosis. During ophthalmologic examination, small, yellow refractile particles (Hollenhorst plaques) may be seen at the branch point of the retinal vessels. These plaques are cholesterol emboli from a carotid artery, aortic arch, or aortic valve plaque. Fisher plugs are caused by platelet emboli and are not refractile.

Noninvasive tests can determine the extent of carotid artery stenosis without the use of arteriography. Candidates for noninvasive testing include patients with cerebrovascular symptoms, those with cervical bruits, and, in some cases, those who are undergoing major vascular procedures (e.g., coronary artery bypass grafting). Noninvasive, yet direct, evaluation of the extracranial carotid arterial vessels is obtained with Doppler ultrasound. The nature of the plaque (soft, calcific, or ulcerated) and its precise location (common versus external versus internal carotid artery) can be determined with duplex ultrasound. The accuracy of imaging is enhanced by combining B-mode ultrasound with Doppler-derived assessments of blood flow velocity (duplex scan). In more than 90% of patients with carotid bifurcation plaque, no further diagnostic test is needed to institute therapy. A limitation of duplex scanning is the inability to assess the intracranial circulation and the origins of the common carotid arteries from the aortic arch. Occasionally, visualization of the carotid bifurcation is impaired by calcification of the vessels.

The definitive study of the extracranial carotid arterial system is arteriography. Arterial injections offer the clearest definition of carotid plaques and potential ulcerations (Figure 26-22). Arteriography is indicated in patients who have a potential aortic arch or intracranial lesion, those with uncertain symptoms, and those in whom the carotid stenosis cannot be clearly visualized on duplex ultrasonography. Complications are rare but can be devastating. They include CVA (approximately 0.5% of cases). As a consequence, most diagnostic angiograms today employ CT technology, which does not require arterial catheterization. These CT angiograms nearly match catheter-based studies in detail and diagnostic quality.

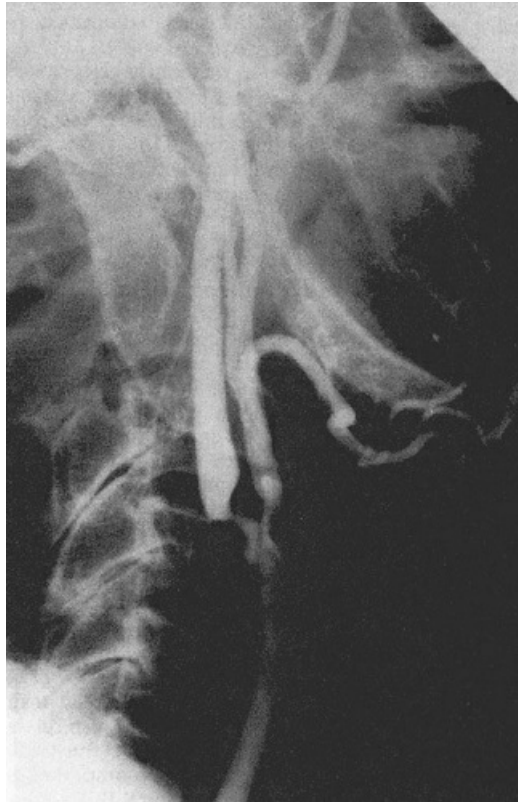

Figure 26-22 Angiogram of an internal carotid stenosis showing an ulcerative and stenotic atherosclerotic lesion at the carotid bifurcation in a patient who has transient ischemic attacks.

Recent improvements in CTA, cerebral MRI, and MRA have led to increased application in patients with carotid occlusive disease. CTA with 3-D reconstruction is as accurate as catheter angiography for carotid and intracerebral vascular evaluation. MRI is useful for evaluation of the brain tissue for infarction, tumor, AVM, and hemorrhage. MRA also provides detailed visualization of the carotid arterial system without requiring arterial puncture and injection (Figure 26-23).

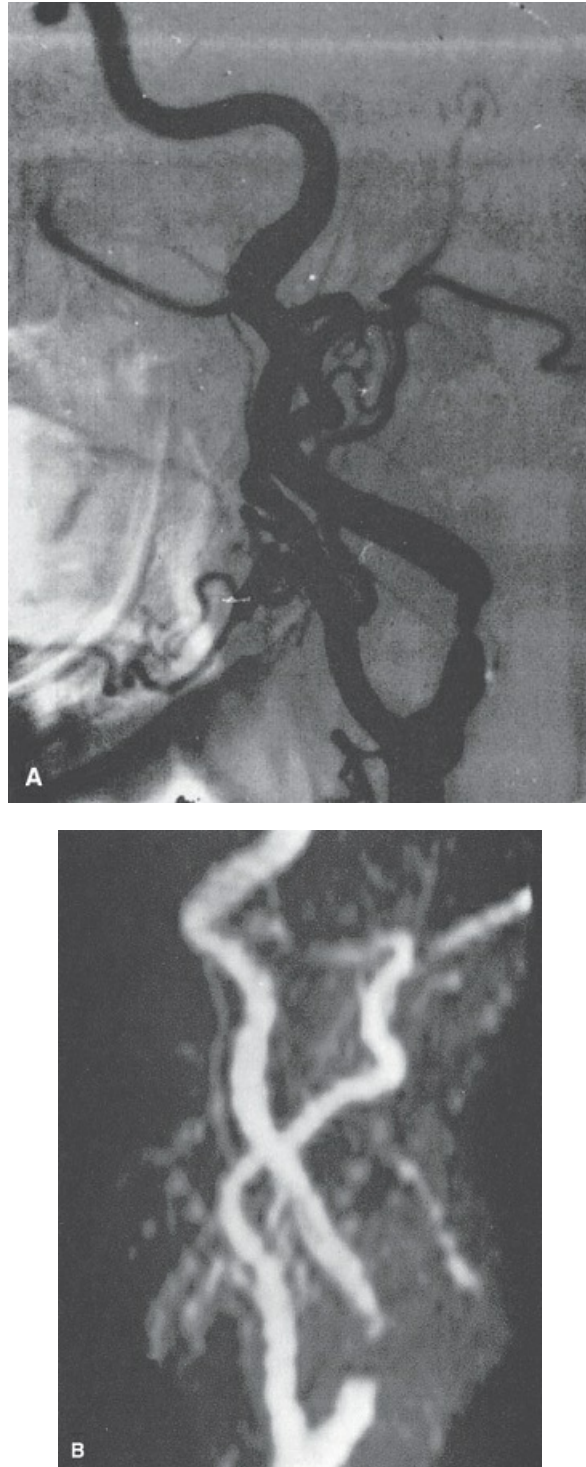

Figure 26-23 A, A conventional cerebral angiogram. B, A magnetic resonance angiogram in the same patient.

Treatment

Medical therapy for cerebrovascular disease is directed at the control of risk factors (hypertension, smoking, diabetes, and hyperlipidemia) and anticoagulation (warfarin) or administration of antiplatelet drugs (aspirin, clopidogrel). Anticoagulation and antiplatelet therapies are most commonly used in patients with ulcerative nonstenotic lesions or severe intracranial disease because surgical therapy would not change the natural history of the disease process. A prospective randomized study (North American Symptomatic Carotid

Endarterectomy Trial) evaluated the treatment of patients with internal carotid artery stenosis and cerebrovascular symptoms. After 2 years of follow-up, researchers found that in symptomatic patients who had more than 70% ipsilateral stenosis and were managed with antiplatelet therapy alone, the risk of CVA or death was approximately 26% compared with 9% in patients who were treated with operative repair of the carotid through CEA. The risk in symptomatic patients with 50% to 69% stenosis was also reduced with CEA.

Asymptomatic patients with documented 60% or greater carotid stenosis were studied in the Asymptomatic Carotid Atherosclerosis Study (ACAS). The risk of stroke in the medically managed group was calculated at 11% in 5 years. CEA reduced the risk to 5%. Although not as dramatic as the reduction in symptomatic patients, these findings firmly established the role of CEA in the prevention of stroke in properly selected patients with significant carotid stenosis. However, aggressive risk factor management, which was not used during ACAS, makes surgical and medical treatment of asymptomatic carotid stenosis comparable.

In experienced hands, the morbidity and mortality rates for CEA are <2%. Recurrent lesions may occur in as many as 10% of endarterectomized arteries, so long-term follow-up with serial ultrasonography is advised. Restenosis within 2 years usually represents intimal hyperplasia, whereas late recurrence is usually a manifestation of recurrent atherosclerosis.

Carotid angioplasty with placement of a metallic stent (carotid stenting) has been evaluated and is being used with increasing frequency to treat symptomatic carotid stenosis. The recent carotid revascularization endarterectomy versus stenting trial (CREST) showed comparable overall results: patients with carotid angioplasty had more postprocedure strokes but fewer MIs, and patients who underwent endarterectomy had fewer strokes but more MIs. More recent studies have shown that there is a significant learning curve associated with carotid artery stenting and only experienced interventionalists should be performing these procedures.

All patients with carotid stenosis, whether asymptomatic or symptomatic, must be on antiplatelet (aspirin or clopidogrel) therapy, statins, and β -blocker therapy, unless one is contraindicated.

Vertebral Basilar Disease

The classic syndrome of vertebral basilar insufficiency is subclavian steal syndrome, which is associated with subclavian or innominate artery occlusive disease. Symptoms occur when an occlusive lesion that is located proximal to the origin of the vertebral vessel decreases perfusion pressure in the subclavian artery. The vertebral artery then functions as a collateral pathway to the arm circulation. During arm exercise, vascular resistance in the arm decreases, and flow is reversed in the vertebral artery. As a result, basilar arterial blood flow and perfusion pressure are decreased (Figure 26-24). Symptoms of posterior cerebral and cerebellar ischemia are common and include light-headedness and syncope correlated with arm exercise. Supraclavicular bruits are often detected, and blood pressure in the ipsilateral brachial artery is usually reduced by at least 15 mm Hg. Because of the increased length of the left subclavian artery relative to the right, there is a three-to-four times increased incidence of left subclavian stenosis and subclavian steal syndrome.

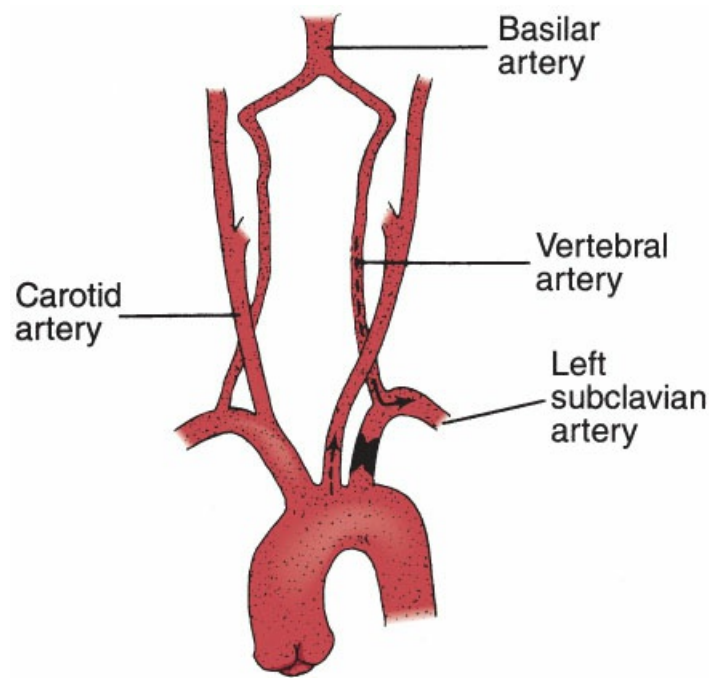

Figure 26-24 Subclavian steal syndrome. Proximal occlusion of the left subclavian artery causes retrograde flow of blood through the left vertebral artery, “stealing” blood from the basilar circulation and causing transient dizziness and syncope with arm exercise.

In patients with associated carotid artery stenosis, CEA alone may relieve the symptoms of vertebral basilar insufficiency by increasing collateral flow to the posterior cerebral artery and cerebellum. However, in most symptomatic patients with subclavian steal syndrome, the most effective procedures are either carotid–subclavian bypass, reimplantation of the subclavian artery into the proximal common carotid artery, or subclavian angioplasty. These procedures restore normal blood flow to the subclavian artery and allow antegrade perfusion of the vertebral artery.

VENOUS DISEASE

Venous disease is one of the most common medical conditions affecting adults. Approximately 40% of adults have some form of venous disease including varicose veins, postthrombotic syndrome, venous ulcers, and telangiectasias (spider veins). An adult has a 6% probability of having a venous ulcer within his or her lifetime. The incidence of venous diseases increases with age, so that 70% of adults over the age of 70 have some form of chronic venous disease.

Acute venous disease, primarily deep vein thrombophlebitis (DVT), is responsible for many unexpected deaths in hospitalized patients, particularly post surgery. In 2008, the Surgeon General issued a “call to action” for physicians to reduce preventable deaths from DVT by using more aggressive prevention measures. Currently, all surgical patients must have consideration given to some form of prophylaxis when they undergo a procedure that has a significant risk of DVT.

Anatomy

The venous system is divided into central and peripheral systems. The central venous system includes the

inferior and superior vena cava, iliac veins, and subclavian veins. The peripheral venous system includes the upper and lower-extremity venous systems as well as the venous drainage of the head and neck region. The extremity veins are further classified as either superficial or deep (Figure 26-25). The superficial system of the lower extremity is composed of the great and small saphenous veins and their tributaries. The deep venous system is composed of the large veins that travel with the major arteries of the extremity. The common femoral, femoral, and profunda femoral veins parallel the arteries of the same names. Recently, the “superficial femoral” vein was renamed the “femoral” to avoid confusion and assure appropriate concern for the risk of pulmonary embolism if this deep vein develops thrombosis. The anterior tibial, posterior tibial, and peroneal veins are almost always paired; therefore, the calf has six primary deep veins, in contrast to three primary arteries.



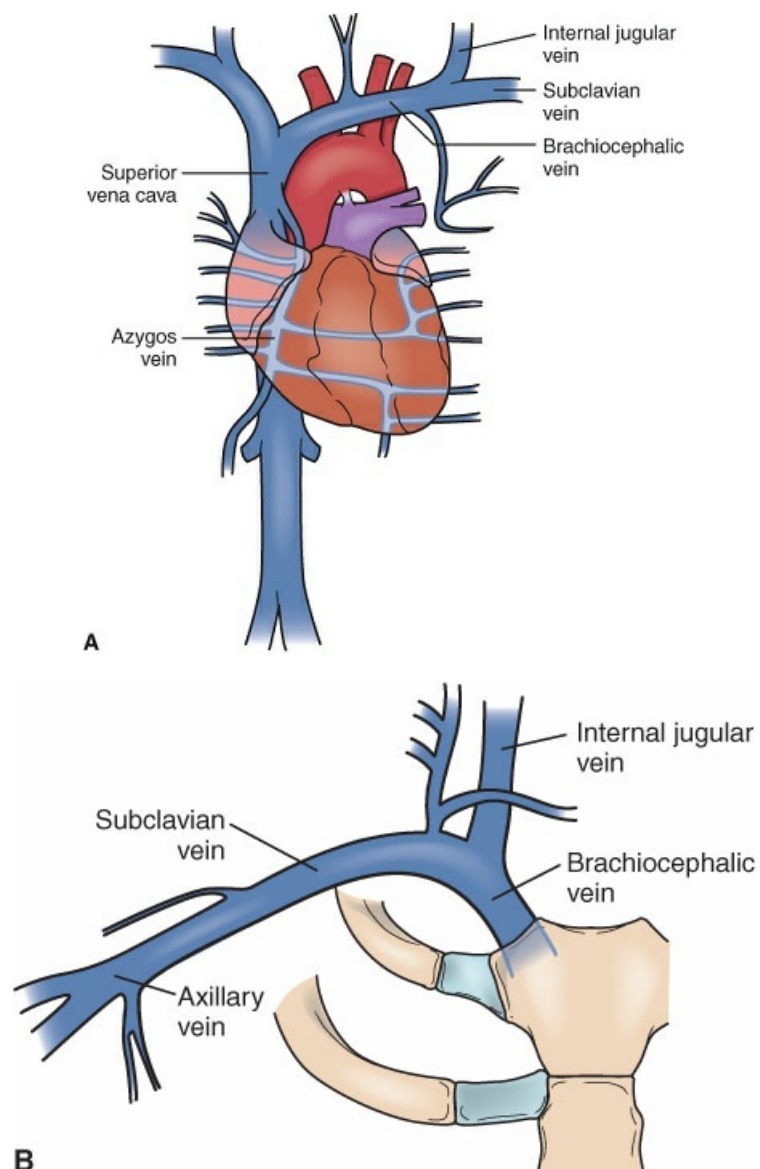

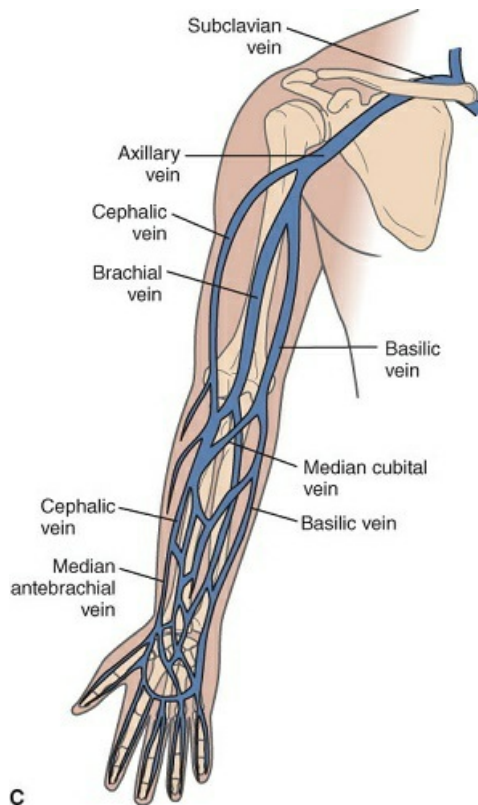

Figure 26-25 **A**, The chest wall, upper limb, and head drain into the superior vena cava. **B**, Blood from the upper limb, neck, and face drain into the axillary and external jugular veins, respectively. **C**, The arm veins drain from both superficial and deep veins into the axillary and subclavian veins.

Unidirectional flow back to the heart is maintained by a series of bicuspid vein valves. These vein valves prevent reflux of blood back toward the lower extremity during standing. The superficial and deep venous systems are connected by perforating veins that direct blood from the superficial system to the deep system. Incompetence of the valves in the deep or perforating veins, as a result of congenital defects, scarring, or distension, allows retrograde flow from the deep system into the superficial system. If severe and long-standing enough, such reflux will cause varicosities, chronic venous insufficiency, and eventually venous ulcerations. Venous ulcers are an important healthcare problem, resulting in disability, lost workdays, huge costs, and serious lifestyle changes.

Physiology

The muscular compartments of the calf are critically important in the venous circulation. Muscular contraction increases pressure within the compartments, forcing blood back to the heart. Unlike the deep veins, the superficial veins are not surrounded by muscular compartments and therefore are not emptied by muscular contraction. The venous pressures in the standing and supine position reflect the critical role of the valves, muscular contraction, and the position of the patient (Figure 26-26).

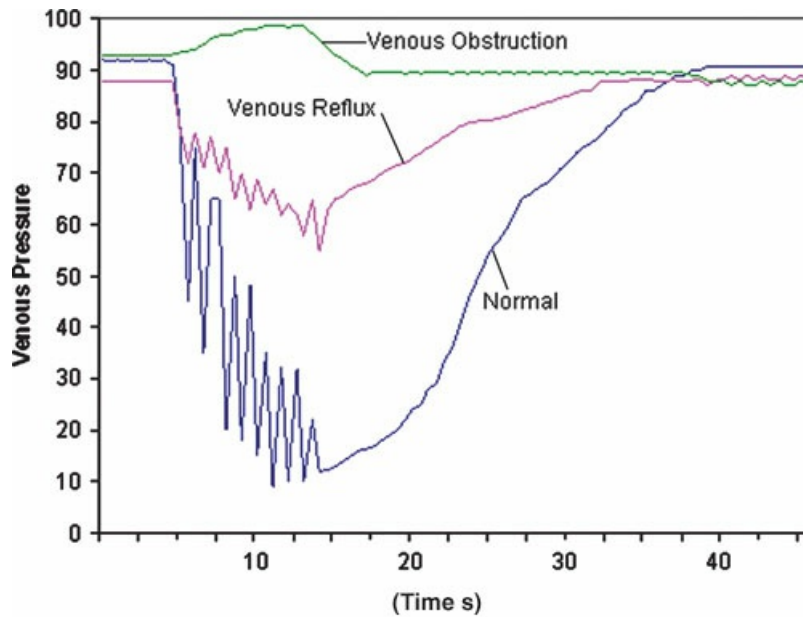

Figure 26-26 Graph showing venous pressure. The lower-extremity venous pressure starts high, but with walking, the pressure is significantly reduced. When walking is completed, the pressure rises gradually. When there is venous insufficiency, the pressure does not fall as rapidly and then returns to a higher pressure.

Pathology

In 1856, Virchow identified a triad of risk factors for DVT. It included stasis, venous endothelial injury, and hypercoagulable states. Although many other risk factors, including pregnancy, the use of oral contraceptives, a history of DVT, surgical procedures, sepsis, and obesity appear independent, they can all be placed into one of these categories. Bony and soft tissue trauma to the legs is one of the most common causes of endothelial injury and DVT.

Once the valves are damaged from DVT, the ambulatory venous pressure becomes much higher and results in stasis and venous distension, which may injure the venous endothelium and allow protein to leak into the subcutaneous tissue, causing inflammation in the interstitium. The end result of this process, which occurs over years, is *lipodermatosclerosis*, or scarring of the subcutaneous tissue in the limb. It invariably occurs in the region of the leg where the pressure is the highest in the standing position, which is called the “gaiter zone” of the leg (Figure 26-27). The pathophysiology of venous disease is generally caused by obstruction of the venous system, venous valvular insufficiency, or elements of both.



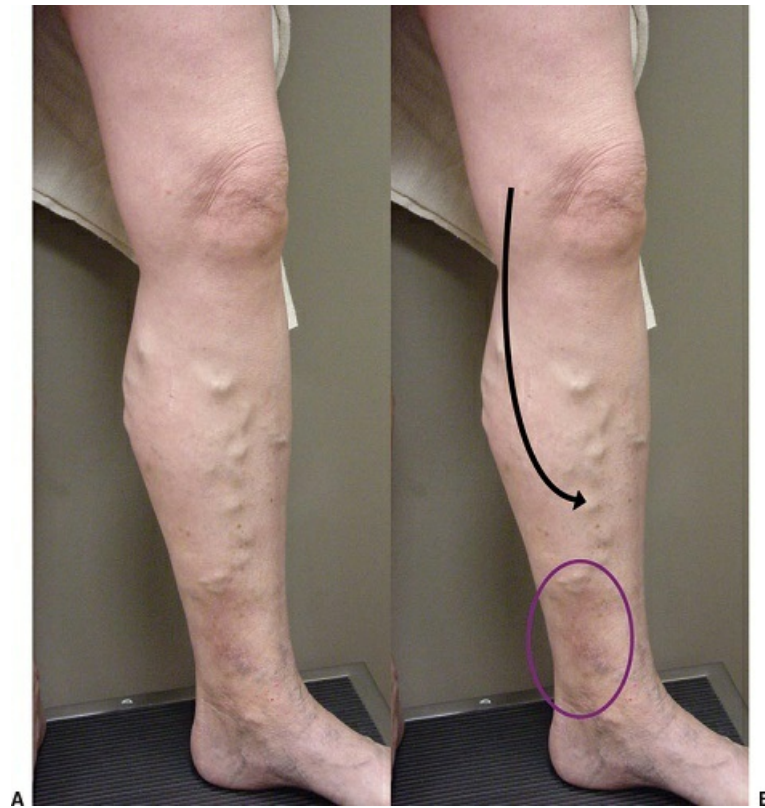

Figure 26-27 A, Varicose veins often occur when the proximal saphenous vein becomes incompetent and there is reflux down the saphenous vein and into the tributaries. B, This reflux causes visible varicosities and even pigmentation in the “gaiter” zone at the level of the ankle, which is circled in purple.

Superficial Vein Thrombosis

Superficial vein thrombosis (SVT) causes swelling, erythema, and tenderness along its course. Patients with varicose veins are at risk for thrombosis of the superficial veins and SVT. In addition, there are many iatrogenic causes of SVT, including insertion of IV catheters and sclerotherapy. When a superficial vein thromboses, there is often pain associated with swelling and inflammation around the vein. Patients who have superficial thromboses are managed with nonsteroidal anti-inflammatory agents and warm compresses. Low-molecular weight heparins have also been used for 4 to 6 weeks to improve symptoms. Occasionally, the vein is so tender that the best treatment is excision of the involved vein. After the thrombosed vein is transected, the thrombus can be extracted and there is immediate pain relief. In addition, thrombectomy of superficial thrombosed veins improves the cosmetic appearance of the skin overlying the vein and reduces pigmentation of the skin.

Deep Vein Thrombosis

Approximately 900,000 patients per year have DVT. If pulmonary thromboembolism occurs, in-hospital mortality rates are as high as 10%.

Clinical Presentation

As many as 50% of episodes of hospital-acquired DVT are asymptomatic. The remaining patients have local pain secondary to inflammation and edema. DVT of the left iliac venous system is more common than that of

the right iliac venous system because of the potential for compression of the left iliac vein by the aortic bifurcation and crossing of the right iliac artery (May-Thurner syndrome; Figure 26-28). Unfortunately, in a small percentage of patients, the first symptom of DVT is pulmonary embolism.



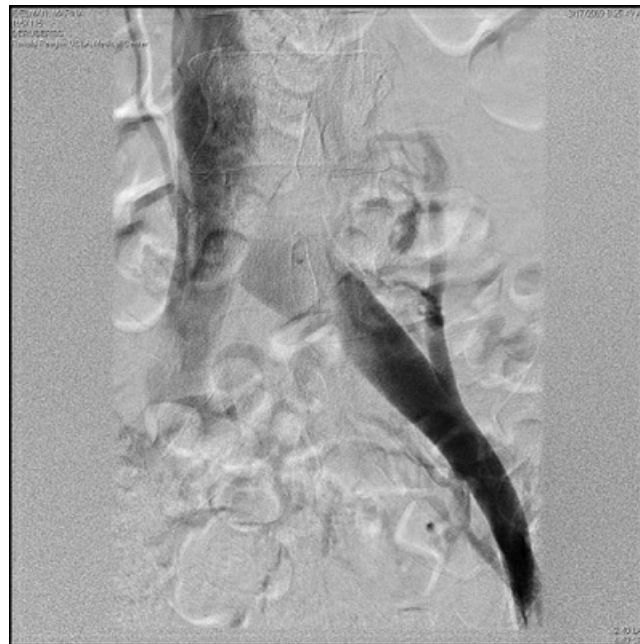

Figure 26-28 This venogram of the iliac veins and vena cava shows compression of the left iliac vein by the right iliac artery. The area of compression, when severe, leads to May-Thurner syndrome, in which a patient develops left leg swelling with exercise and venous thrombosis distal to the site of compression.

Diagnosis

Physical examination of a patient with a lower-extremity DVT may show unilateral extremity swelling or pain. Calf pain precipitated by dorsal flexion of the foot (Homan's sign) is present in fewer than 50% of cases. Because the accuracy of diagnosis based on clinical and physical examination alone is only 50%, more objective diagnostic studies are needed to confirm the presence of DVT before treatment. In addition to DVT, the differential diagnosis of acute edema and leg pain includes trauma, ruptured plantaris tendon, infection, lymphangitis, muscle hematoma, and ruptured Baker's cyst.

The accuracy of duplex ultrasound (duplex scan) is >95% in diagnosing DVT because it can characterize venous blood flow and visualize the venous thrombus (Figure 26-29). A Doppler ultrasound can document the loss of the normal augmentation of venous flow with distal compression and the variation of venous flow with respiration. Normally, lower-extremity venous flow decreases with inspiration as a result of increased intra-abdominal pressure. The accuracy of duplex scanning is reduced in the tibial veins because of the difficulty in visualizing these small veins within the muscular compartments. In unusual cases, CT scans of the abdomen and pelvis, with IV contrast material, may aid in the diagnosis of pelvic and vena caval thrombosis. The use of blood tests that measure the degradation of thrombus (D-dimer) can also be used as a screening test for DVT, particularly in the outpatient and emergency room setting where it is costly to bring in a technician to test each patient with duplex ultrasound who has leg pain. D-dimer is a sensitive but not specific screening test for DVT and should be followed by duplex ultrasound if it is positive. Venography is rarely

performed for a diagnosis of DVT but is frequently used prior to a thrombolysis of DVT.

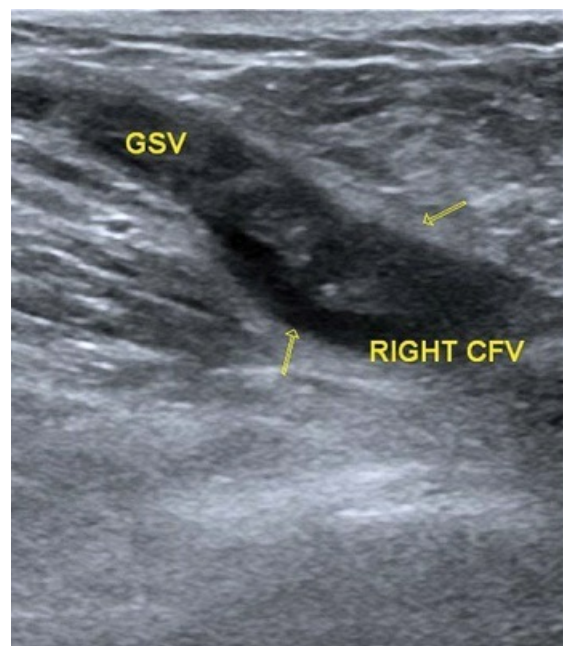

Figure 26-29 Duplex scan. CFV, central femoral vein; GSV, great saphenous vein.

Evaluation for hypercoagulability with measures of protein C, protein S, antithrombin III, factor V Leiden, prothrombin mutation, and anticardiolipin antibodies should be performed in patients with spontaneous (unprovoked) DVT.

Prophylaxis

DVT and pulmonary embolus are significant risks for patients undergoing major surgery. Preoperative prophylaxis has an impact in reducing DVT and should be used routinely for patients who undergo major surgical procedures. Prophylactic measures include mechanical therapy (intermittent segmental compression device), early ambulation, and pharmacologic therapy (with subcutaneous heparin or warfarin). Patients can be stratified for risk of DVT; advanced age, long procedures, patients with cancer, and patients with prior DVT are particularly vulnerable.

Treatment

The goals of treatment of DVT include reducing the risk of pulmonary embolus, preventing further propagation of the venous thrombus, and reducing the damage to the deep venous valves, so that long-term chronic venous insufficiency does not occur. The classic primary therapy includes anticoagulation with heparin; this can be administered in both inpatients and outpatients. After the patient is adequately anticoagulated with heparin, long-term anticoagulation is begun with warfarin (Coumadin). Warfarin therapy is monitored to maintain a therapeutic international normalized ratio of 2 to 3. Sodium warfarin inhibits the vitamin K-dependent factors for both the procoagulant factors (II, VII, IX, X) and the anticoagulant factors (protein C and protein S). Because the half-lives of protein C and protein S are less than those of the procoagulant factors, for a short time after the initiation of warfarin therapy, even appropriately treated patients may become hypercoagulable. Warfarin skin necrosis is a rare but catastrophic complication of this

rare hypercoagulable state that can cause significant loss of skin. For this reason, heparin anticoagulation is maintained during the beginning of warfarin therapy. Contraindications to anticoagulation therapy include bleeding diathesis, GI ulceration, recent stroke, cerebral AVMs, recent surgery, hematologic disorders (e.g., hemophilia), and bone marrow suppression as a result of chemotherapy.

In the last few years, several novel oral anticoagulant drugs have come to market that allow immediate anticoagulation. As such, they do not require heparinization prior to initiating the oral anticoagulant. These drugs also have the benefit over warfarin that they do not require monitoring because they have stable bioavailability when taken as directed. They have similar risks of bleeding to warfarin, but it is important to be aware that currently all but one of these drugs has no antidote. If there is a need for rapid reversal of the anticoagulant (as in trauma or emergent need for surgery), significant transfusions with fresh frozen plasma may be required, or prothrombin complex concentrates, which contain pooled human coagulation factors, may be useful.

Anticoagulation therapy prevents further propagation of the thrombus but does not actually dissolve or lyse the existing thrombus. Fibrinolysis occurs gradually through the endogenous plasminogen system or may be stimulated by the administration of an exogenous thrombolytic agent such as tPA. Definite indications for thrombolytic therapy include subclavian vein thrombosis, acute renal vein thrombosis, and acute superior vena cava occlusion by the thrombus. The American College of Chest Physicians recommends thrombolysis in patients with iliofemoral DVT, symptoms for <14 days, good functional status, life expectancy of >1 year, and a low risk of bleeding. In addition, mechanical thrombectomy devices are increasingly being used, because they allow concentration of the agent in the vein that is occluded, and limit the dissemination of the agent into the systemic circulation. Mechanical devices also reduce the time needed to recanalize the occluded deep vein and therefore reduce complications from thrombolysis. It is still uncertain whether venous valvular function can be preserved with successful thrombolytic therapy, but evidence is supporting a more aggressive approach for most patients with DVT who are otherwise healthy. Contraindications to thrombolysis include recent surgery or trauma, recent stroke, and recent bleeding. Mechanical thrombectomy has fewer contraindications because of the isolation of the thrombolytic agent in the thrombosed vein. Surgical thrombectomy is rarely indicated and is usually reserved for cases of limb-threatening ischemia. Even in complete iliofemoral thrombosis with massive edema (phlegmasia cerulea dolens or phlegmasia alba dolens), mechanical thrombectomy devices or thrombolysis are the primary treatment modalities.

Pulmonary Embolism

Pulmonary embolism results from the migration of venous clots to the pulmonary arteries. Clots may originate in any large vein, especially those that arise from the iliac, femoral, and large pelvic veins. Patients with hypercoagulable conditions are predisposed to DVT and pulmonary embolism.

Clinical Presentation

Patients with pulmonary embolism may have no specific clinical findings or may have massive cardiovascular collapse. The classic clinical presentation (Table 26-4) includes pleuritic chest pain, dyspnea, tachypnea, tachycardia, cough, and hemoptysis. Right-sided heart strain is seen on electrocardiogram (EKG).

TABLE 26-4 Clinical Presentations of Pulmonary Embolus**Pleuritic chest pain (70%)****Dyspnea and tachypnea (80%)****Tachycardia (45%)****Hemoptysis (25%–30%)****Associated findings****Cough and rales****Right heart failure**

Prevention

The use of support hose and prophylactic anticoagulation is indicated in patients who have a high risk of pulmonary embolism, with the indications being similar to those who have a high risk of DVT and were mentioned earlier.

Diagnosis

The definitive diagnosis of pulmonary embolism is made by CT scan of the chest, ventilation–perfusion lung scan, or pulmonary angiogram. A wedge-shaped or lobar defect seen on perfusion scan without a ventilation deficit indicates a high probability of pulmonary embolism. Chest CT scan often shows both the thrombus in the pulmonary artery and the infarcted lung parenchyma. Pulmonary angiogram has specificity and a sensitivity of >98%, but it is an invasive procedure.

Chest radiography is rarely diagnostic for pulmonary embolus. A pleural effusion is present in as many as one-third of patients with pulmonary embolus. The classic wedge-shaped region of atelectasis from a pulmonary embolus is rarely noted. Chest radiography is most useful for ruling out other potential pulmonary pathology.

Treatment

The primary therapy for pulmonary embolism is anticoagulation to prevent further emboli and clot propagation. If the patient is hemodynamically unstable, inotropic support may be required. If the patient remains stable but is compromised as a result of the pulmonary embolus, thrombolytic therapy is considered. There is no direct correlation between clot size, cardiopulmonary dynamics, and other risk factors and survival in patients with acute embolism. Multiple small emboli cause cardiovascular collapse as often as massive emboli.

If a patient with lower-extremity or pelvic venous thrombus has a contraindication to anticoagulation or has had a pulmonary embolism while anticoagulated (failure of anticoagulation), a mechanical filter device can be placed in the inferior vena cava. This device traps emboli before they reach the pulmonary artery. Vena caval filters are permanent or removable and can be placed with a percutaneous catheter from either the internal jugular vein or the femoral vein. These filters should be removed as soon as they are no longer needed to prevent long-term complications such as filter migration, vena caval perforation, or occlusion.

Varicose Veins

Incidence

Venous disease, including varicose veins, spider veins, and postthrombotic limbs with edema and ulcers, is among the most common diseases in the United States. It is estimated that more than 40% of the adult population has varicose veins and that 6% of adults will develop a venous ulcer during their lifetime. In addition, the recurrence of the end-stage manifestation, venous ulcers, is high, and most patients live for long periods with open ulcers, punctuated with periods of healing. Consequently, venous problems are not only extremely common but also important to the entire healthcare system.

Anatomy

Knowledge of venous anatomy is critical to understanding venous disease. The superficial, perforating, and deep systems interconnect (Figure 26-30), with blood flowing from the superficial to the deep system, and with valves preventing reflux from proximal to distal and from the deep to the superficial systems. Because 85% to 90% of the venous return is in the deep system, establishing its presence and patency is a key to treatment, and removal of the superficial veins has little consequence on blood flow physiology as long as the deep system is patent.



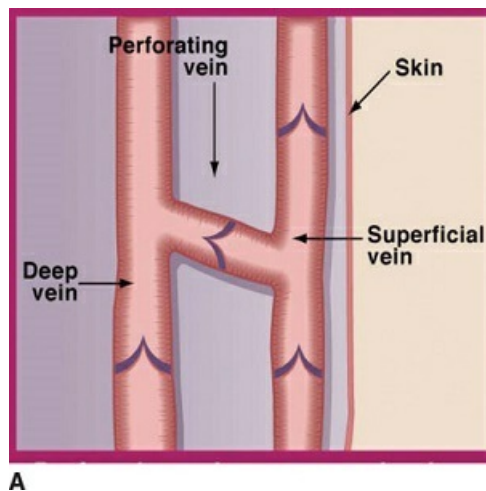

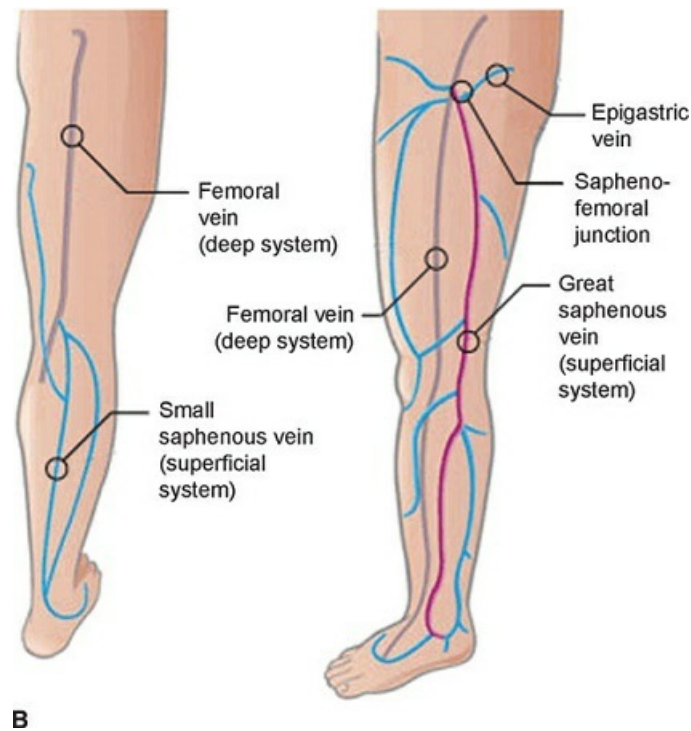

Figure 26-30 Venous anatomy. A, The superficial and deep venous systems are parallel, with multiple perforating veins connecting them. B, The superficial and deep venous systems are illustrated in two drawings of the leg.

Primary Varicose Veins

Superficial veins are often not associated with other perforating or deep venous involvement and are therefore considered “primary.” The most common cause of primary varicose veins is the development of incompetence of the venous valve at the junction of the saphenous vein with the femoral vein in the inguinal region. Incompetence of this valve results in proximal vein dilation and progressive incompetence of distal valves and veins. Eventually, the dilated vein results in incompetence of the entire saphenous vein as well as tributary (branch) veins. The visible portion of the incompetent veins is usually in the calf, where they are closer to the skin. In spite of proximal incompetence, many patients request treatment only when the calf veins become visible.

Symptoms

Superficial varicose veins cause symptoms of heaviness and fatigue after prolonged standing, night cramps, and occasionally ankle edema, superficial thrombophlebitis, or hemorrhage from superficial veins.

Diagnosis

Although physical examination is helpful in establishing the presence of varicose veins, the critical determinant of the approach to treatment is the competence of the saphenofemoral junction valve, which cannot be determined by physical examination. Duplex ultrasound is the best diagnostic test for valve incompetence and should be used in all patients with symptoms. If the saphenous vein is not assessed for competency, then an incompetent saphenous vein may be left in place, leading to recurrence. Venography is now rarely used and may cause phlebitis. Plethysmography assesses reflux in the superficial and deep system,

but has little role in primary varicose vein evaluation.

Treatment

The treatment of primary varicose veins has changed dramatically in the past 10 years, and, like many areas of surgery, has become less invasive.

1. “Stripping” of the saphenous vein. The saphenous vein may be removed by a technique of stripping, where the vein is exposed at each end and then removed by passing a disposable or metal catheter up the vein from the ankle or knee. A suture is tied around the vein at the saphenofemoral junction and the vein is then removed or “stripped.” This technique is being used less frequently, because it is associated with a slightly longer patient recovery with more postoperative pain than minimally invasive approaches.
2. Saphenous ligation. Ligating the saphenous vein flush with the femoral vein in the fossa ovalis can eliminate the saphenous reflux. Although this technique eliminates reflux, there is a higher recurrence with ligation than with stripping. Ligation is particularly indicated in patients with very large proximal saphenous veins that measure >1.5 cm.
3. Endovenous closure with radiofrequency ablation (RFA) (Figure 26-31), endovenous laser therapy, ultrasound-guided foam sclerotherapy, or mechanicochemical closure of the saphenous vein. These techniques are the least invasive and are performed by accessing the saphenous vein below the knee with a needle, using ultrasound guidance. In RFA or laser therapy, a wire is then passed into the vein, followed by a sheath and then a radiofrequency or laser catheter. After the catheter has been passed up to the saphenofemoral junction, the catheter is used to heat the vein. The heat contracts collagen and thromboses the vein, leading to closure.
4. Branch vein excision by micro incision (stab phlebectomy) (Figure 26-32). The tributary branches of the saphenous vein can be removed with small incisions that allow the vein to be visualized and removed with small crochet hooks, instruments, or clamps. The resulting scars are very small and nearly invisible.



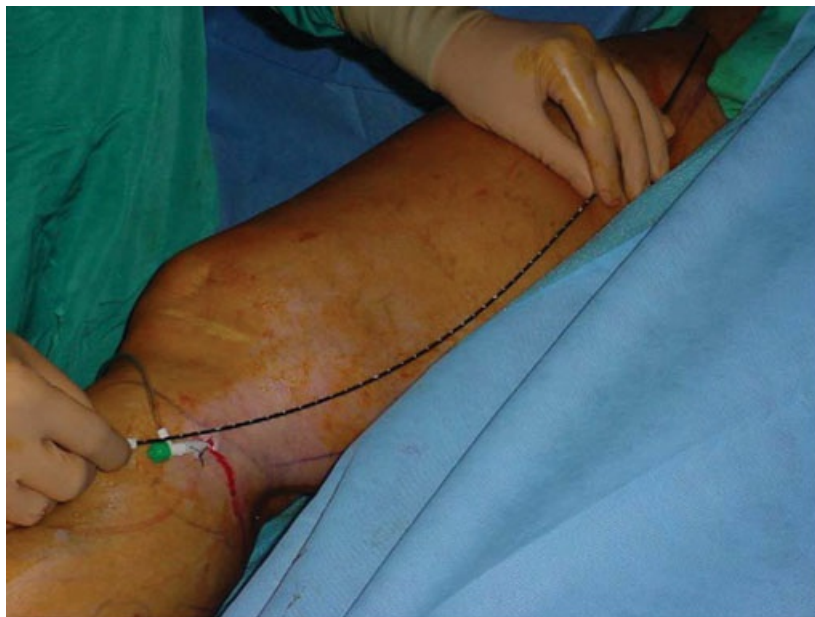

A



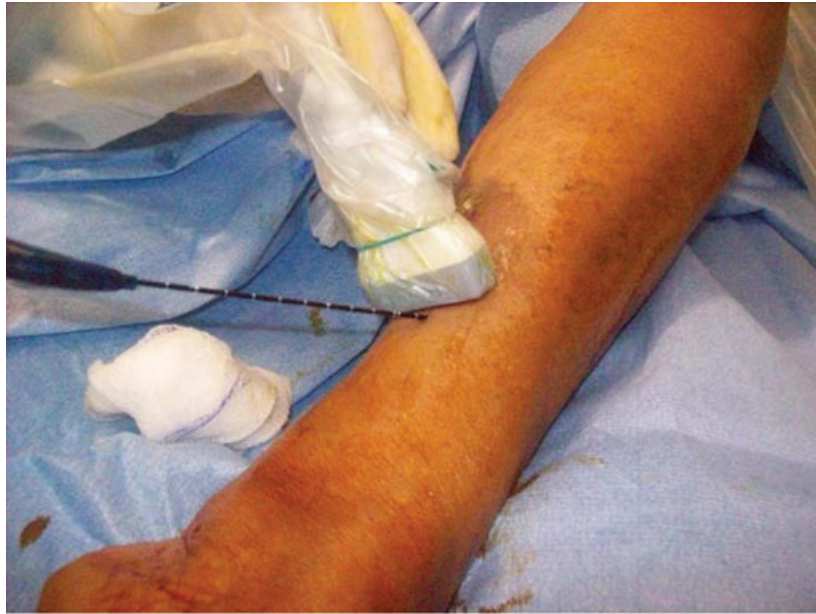

B



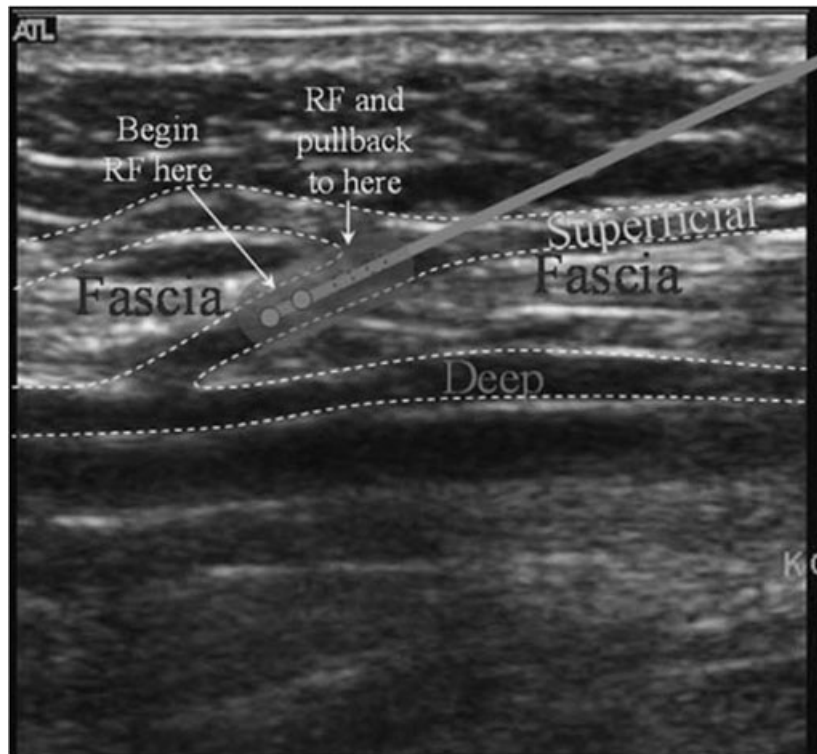

C

Figure 26-31 Endovenous closure with radiofrequency (RF) ablation. Endovenous ablation of the great saphenous and perforator veins is performed by placing a catheter into the vein (A) and then heating the tip of the catheter until the vein contracts, closing the incompetent perforator vein (B, C).

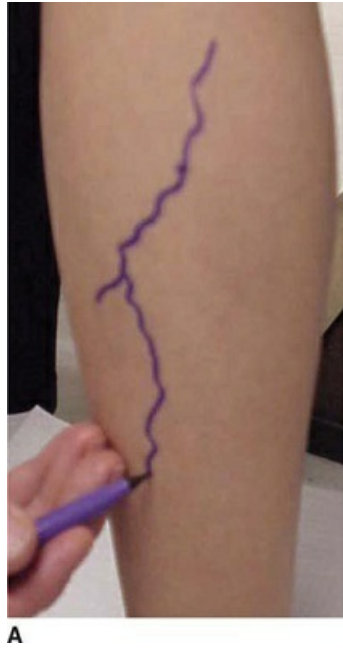

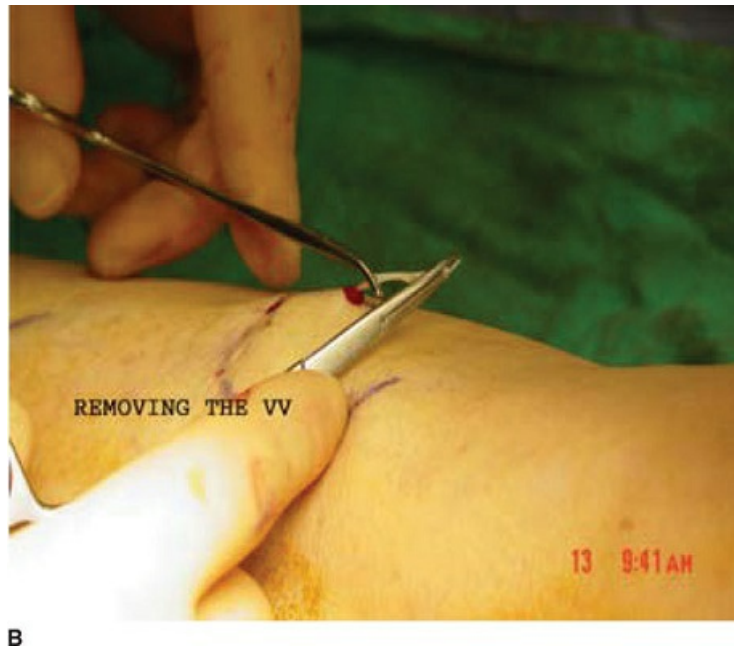

Figure 26-32 Microphlebectomy or “stab” phlebectomy is a technique for removing tributary or branch veins by making a small incision adjacent to the vein, which is marked in the standing position (A), and then removing it with a crochet-hook-like instrument (B). The ends of the avulsed veins are not tied and bleeding is controlled with compression.

Chronic Venous Insufficiency

Chronic venous insufficiency is a direct result of local venous hypertension. Causes of venous hypertension include deep venous valvular incompetence, venous obstruction as a result of intrinsic or extrinsic compression, and reflux from perforating veins.

The clinical manifestations of chronic venous insufficiency are chronically swollen legs, hyperpigmentation, and venous ulceration. The leg is typically swollen and pigmented in the “gaiter” zone of

the ankle. The pigmentation is a reflection of inflammation and chronic venous hypertension, which is worsened in the standing position. The term *lipodermatosclerosis* refers to the end stage of venous hypertension, when the chronic venous hypertension leads to pigmentation and fibrosis of the tissue around the ankle.

Diagnosis

Physical examination shows an orange-brown skin discoloration at the level of the ankle (Figure 26-33) with hemosiderin deposition, lower-extremity edema, superficial varicosities, and/or ulceration. Venous stasis ulceration usually occurs at the medial and lateral malleoli of the ankle. These chronic changes in the lower extremity occur as a result of venous hypertension and are usually postthrombotic, but may also be caused by congenital deep valvular incompetence and severe obesity.



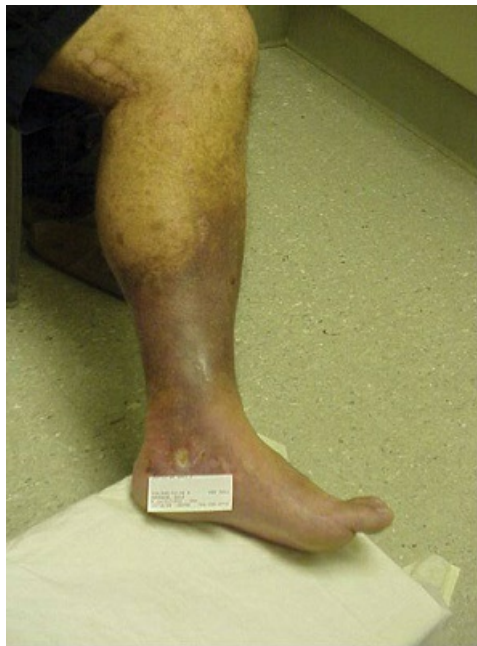

Figure 26-33 Lipodermatosclerosis occurs in the “gaiter zone” of the calf and ankle and is a combination of pigmentation and subcutaneous fibrosis.

Noninvasive vascular laboratory evaluation includes venous duplex ultrasonography, which allows visualization of venous flow as well as reflux through incompetent deep and perforator venous valves. Likewise, a duplex scan can directly visualize a deep vein chronic occlusion or note the inability of the vein to be compressed secondary to venous thrombus. If the noninvasive duplex scan is not diagnostic, MRI/MRV or CT venogram may be necessary.

Treatment

The initial management of chronic venous insufficiency with lower-extremity lipodermatosclerosis is the use of gradient compression stockings. Unfortunately, compliance is poor in many patients, because they do not see the immediate benefit of the support hose and dislike the cost of the hose and the discomfort associated with wearing them. In patients with venous ulceration, wound care is required to promote healing. Proper wound care and a tightly applied dressing of three or four layers (Figure 26-34) should be used for compression. Stripping/removal or closure with RFA or laser of the refluxing superficial veins, as well as

interruption of perforating veins, may be necessary to heal venous ulcers. If the wound does not heal, but the refluxing veins and edema are controlled, split-thickness skin grafting may accomplish wound healing.



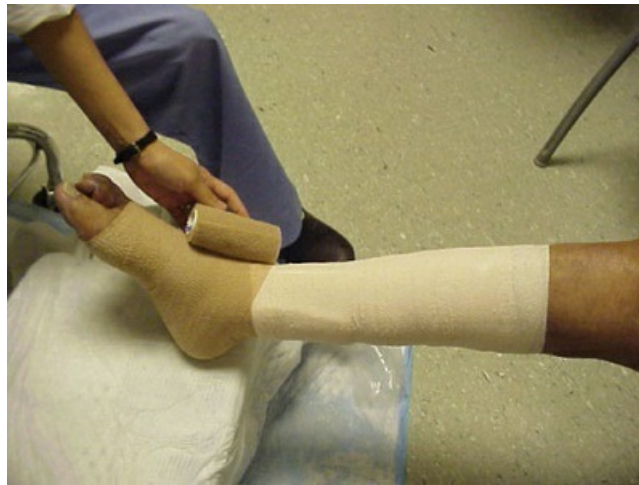

Figure 26-34 To heal, venous ulcers require uniform compression with pressures of 30 to 40 mm Hg, which reduces the leg edema and collapses the superficial and perforating veins.

VASCULAR TRAUMA

Blood vessels are injured directly by penetrating trauma (e.g., stab and gunshot wounds), blunt trauma (especially fractures of the long bones), and during surgical exposure of other structures adjacent to blood vessels. In high-speed collisions and falls, vessels may be torn by the shear stress of sudden acceleration or deceleration. Although patients with arterial injuries may have obvious signs such as hemorrhage and absence of distal pulses, the signs of vascular injury are often subtle. Hemorrhage may be occult and confined to soft tissue or body cavities. Other findings associated with vascular injury include arteriovenous fistulae (associated with “to-and-fro” murmurs or palpable thrills), neurologic deficits and paresthesias (as a result of nerve compression by adjacent hematomas), or organ-specific deficits that reflect obstruction of the main arterial supply (e.g., cerebral infarction with carotid artery injuries). A common misconception is that a patient who has an arterial injury must have a reduced or absent distal pulse; however, diminished pulses occur only if the injury restricts blood flow. Further, the presentation is commonly delayed; intimal flaps from deformation or stretching of the endothelial layer may not cause thrombosis for hours or days.

Immediate diagnosis and treatment of arterial injuries is indicated to avoid excessive blood loss and to restore extremity or organ blood flow. If the diagnosis is missed on initial evaluation, late complications may be much more difficult to treat. These late complications include pseudoaneurysms, high-volume arteriovenous fistulae with high-output cardiac failure, and delayed thrombosis from untreated intimal dissections.

The poor reliability of physical diagnosis in accurately assessing the location and extent of vascular injury mandates diagnostic studies whenever arterial injury is suspected. If the patient has a viable extremity with an ABI of 1.0, then limb-threatening arterial injury is unlikely and the vessels that are near the region of trauma can be further evaluated by duplex ultrasound studies. If the extremity is ischemic, angiography is indicated unless the delay puts the limb or organ at risk. Because of the tremendous concussive energy of high-velocity

missiles, extensive damage can result even if the vessels are not in the direct line of the penetrating bullet. Certain types of blunt trauma (especially dislocation of the knees and elbows) are so often associated with arterial injury that duplex ultrasonography or arteriography is prudent even if no symptoms are present.

Although the consequences of venous injury are not as severe as those of arterial trauma, venous laceration must be considered in any patient who has evidence of excessive blood loss and no arterial lesion on angiography. Magnetic resonance venography may be able to confirm and localize the injury, although operative exploration to control bleeding may be more expedient. Venous injury also predisposes the patient to the development of deep venous thrombosis.

Repair of vascular injuries may be as simple as ligation of noncritical vessels or lateral suture (suture repair of the side of the vessel). In some cases, bypass grafts are needed, with resection of the vessel. In these cases, it is preferable to use an autologous vein from an uninjured extremity, because this type of conduit has higher patency and low infection rate, even in the face of contamination. When both arteries and veins of an extremity are injured, repair of both results in a higher limb salvage rate.

OTHER VASCULAR DISORDERS

Arteriovenous Malformations and Arteriovenous Fistulae

AVMs result from abnormal embryologic development of the maturing vascular spaces, producing pathologic arteriovenous connections that involve small and medium-sized vessels. There is an equal male-to-female ratio, and the lower extremities are involved two to three times as often as the upper extremities. Although lesions are present at birth, most become clinically significant only in the second and third decade as they gradually enlarge. On palpation, a vibration or “thrill” is often noted over the level of the arteriovenous connection and an accompanying bruit can usually be auscultated. A mass may also be present and cutaneous extension may result in a discolored or pigmented area marking the lesion. Intra-abdominal and retroperitoneal AVMs are less common but can pose more complex diagnostic and management challenges. Diagnosis generally starts with physical examination, but is confirmed with duplex ultrasound and MRI/MRA. CT angiography/venography may also be useful for delineation of feeding vasculature, and conventional angiography/venography may be required for definitive diagnostic purposes as well as therapeutic intervention.

The management of symptomatic, localized congenital AVMs is surgical excision. Symptoms usually consist of pain and swelling associated with the lesion. Significant musculoskeletal disability may result depending on the size and location of the AVM. In larger AVMs, skin ulceration and bleeding are troublesome complications. Rarely, congenital arteriovenous fistulae produce cardiac enlargement and heart failure as a result of increased blood flow. Finally, the location and potentially disfiguring appearance of some AVMs may warrant treatment even in the absence of symptoms.

The treatment of large or diffuse lesions can be extremely difficult and is associated with a high recurrence rate. An alternative or adjunct to surgery is percutaneous intra-arterial embolization of the main feeding artery and/or IV sclerosis of the outflow veins to reduce the amount of blood that is shunted from the arterioles to the venules.

Treatment approaches can sometimes be directed by flow findings on duplex. High-flow lesions generally

have a significant arterial component and require embolization prior to either surgery or sclerotherapy. Low-flow, primarily venous lesions can either be managed conservatively or be sclerosed primarily. In either case, significant soft tissue necrosis and even marked skin ulceration and complex wounds can result. Therefore, these are best treated in a multidisciplinary fashion with a team including vascular, radiologic, plastic, and pediatric surgeons, along with other wound care specialists.

Acquired arteriovenous fistulae are abnormal communications between the arteries and veins, but they usually result from iatrogenic injuries (arterial catheterizations) or penetrating trauma (gunshot or knife wounds). These fistulae are often associated with a false aneurysm and involve large vessels (common femoral artery–common femoral vein fistula). A palpable thrill or audible bruit may be present. Diagnosis is confirmed by duplex ultrasound examination. Venous hypertension, extremity swelling, and venous stasis changes may occur with long-standing arteriovenous fistulae.

All large acquired traumatic arteriovenous fistulae should be repaired to prevent the development of complications (e.g., cardiac failure, local pain, aneurysmal formation, limb length discrepancy in children, chronic venous hypertension). Direct ultrasound-guided compression of postcatheterization arteriovenous fistulae can be effective, especially if the patient is not anticoagulated. Operative intervention requires complete dissection and separation of the involved vessels and appropriate vascular repair. Depending on their location, some arteriovenous communications can be excluded interventionally using covered stent grafts.

Vasospastic Disorders

Episodic digital vasospasm involving the hands and feet was first described by Maurice Raynaud in 1862. Raynaud's syndrome is cold-or emotionally induced episodic digital ischemia. As many as 90% of patients are female, and 50% have an associated autoimmune disease (e.g., scleroderma, lupus erythematosus, rheumatoid arthritis, Sjögren's syndrome). Some develop Raynaud's syndrome from work-related overuse of vibratory machinery. Unilateral Raynaud's syndrome is more common in men and is often associated with proximal arterial disease of the large vessels such as subclavian stenoses or occlusions.

The classic Raynaud's attack has three distinct phases, which occur in sequence (white, blue, red). Exposure to cold initially causes profound vasospasm and blanching of the digits (white). After approximately 15 minutes, cyanosis is evident, caused by venous filling with delayed venous emptying (blue). Later, the digits and hands become hyperemic as vasospasm lessens and flow to the digits is restored (red).

The diagnosis of Raynaud's syndrome is made from the history and physical examination. Coexistent symptoms of connective tissue disorders are often elicited. Laboratory tests (sedimentation rate, complement assay, antinuclear antibody assay) often confirm the immunologic disorders associated with the syndrome. It is important to document all pulses palpated. Doppler evaluation may be helpful if pulses are difficult to feel.

Treatment consists of discontinuing any medications that cause reduced cardiac output or promote vasospasm and that are associated with Raynaud's syndrome (ergotamines and β -blockers). Other pharmacologic agents, especially α - and calcium channel-blocking agents, may be used to reduce the tendency toward vasospasm. Sympathetic blocks with xylocaine are occasionally used for temporary relief, although surgical sympathectomy is not a particularly effective treatment because sympathetic fibers regenerate over time. Revascularization of an ischemic extremity may markedly improve the symptoms in patients with concomitant arterial occlusive disease.

Thoracic Outlet Syndrome

Thoracic outlet syndrome (TOS) is a constellation of clinical problems related to compression of the brachial plexus (neurogenic), arteries (aneurysm and emboli), and veins (Paget-Schroetter syndrome). The neurogenic syndrome is often seen in young and middle-aged women. Symptoms are caused by compression or irritation of the brachial plexus as nerves pass through the thoracic outlet and the costoclavicular space.

Anatomic causes of the syndrome include an elongated transverse process of the seventh cervical vertebra; a fully developed cervical rib; congenital bands in the outlet related to the cervical rib, middle scalene muscle, or anterior scalene muscle; and a narrowed costoclavicular space, often because of a previously fractured rib or clavicle, with callus formation (Figure 26-35).

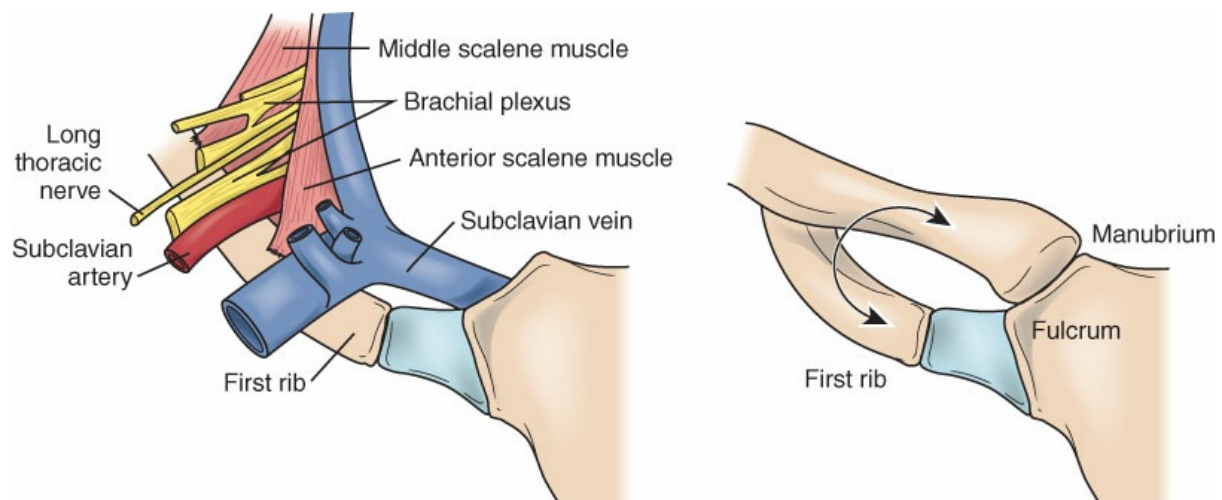

Figure 26-35 Anatomic causes of thoracic outlet syndrome.

Paresthesias of the arm and hand reflect neurologic compression and are much more common than arterial symptoms. When arterial symptoms occur, they include coldness of the hand and arm, pallor, and muscle fatigue. In rare cases, stenosis of the subclavian artery causes an aneurysm (Figure 26-36) and/or emboli to the hand. Subclavian vein thrombosis (Paget-Schroetter syndrome) may also occur (Figure 26-37).

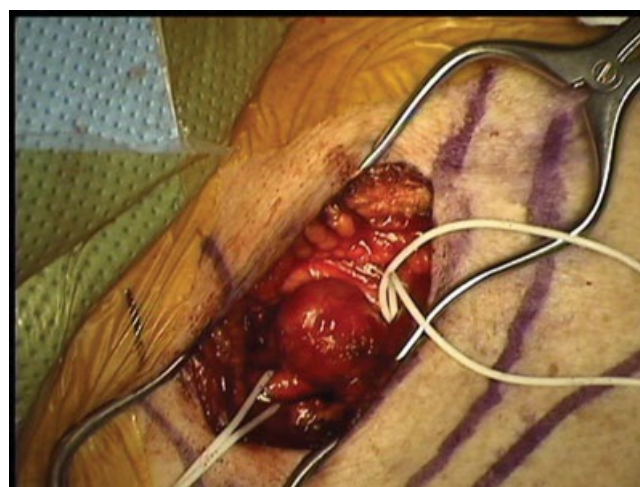

Figure 26-36 Aneurysm of subclavian artery. This photograph shows a subclavian artery aneurysm, which

formed distal to compression from thoracic outlet syndrome.



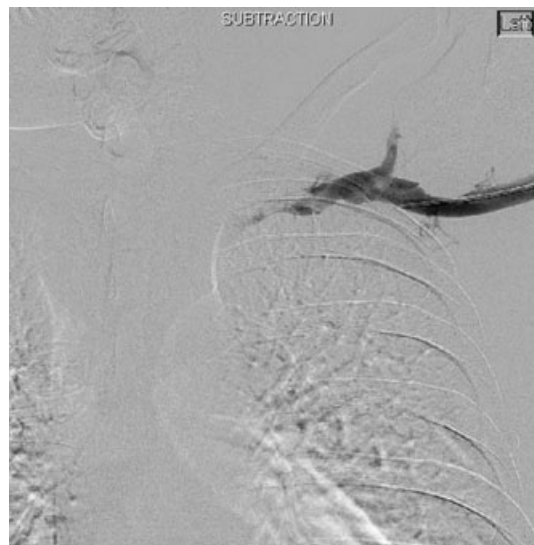

A



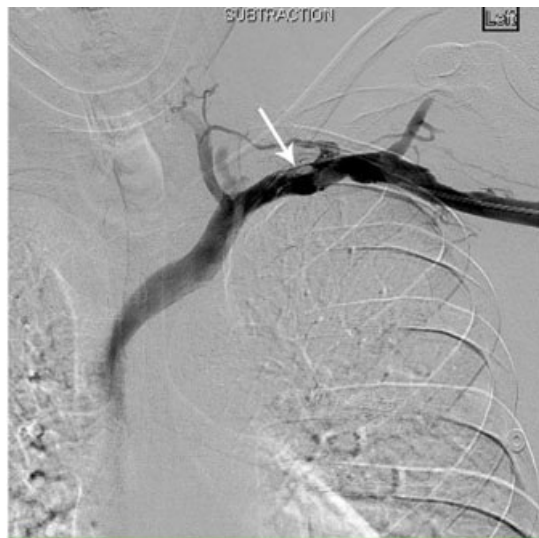

B



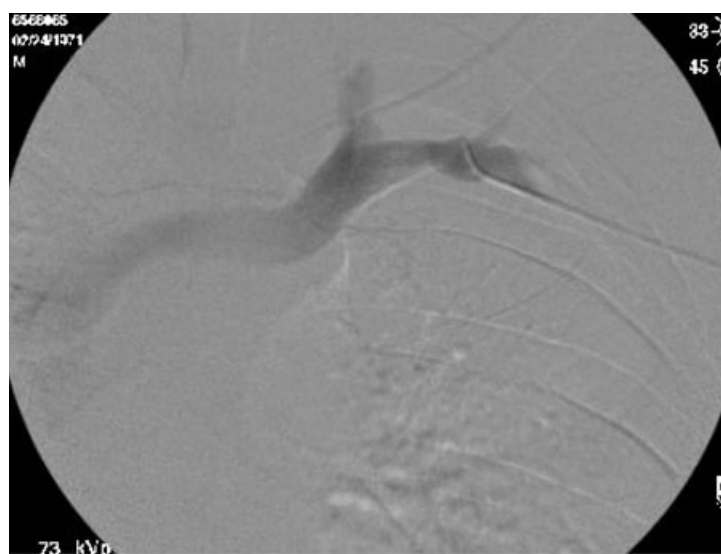

C

Figure 26-37 Subclavian vein thrombosis. Venograms demonstrating lysis of an axillo-subclavian vein secondary to Paget-Schroetter syndrome. **A**, The occluded vein before crossing of the lesion with a wire. **B**, The vein after it has been recanalized, although there is still some residual clot within the vein (*arrow*). **C**, The vein after complete resolution of the thrombus and removal of the first rib. This follow-up venogram was performed 4 months after the initial presentation and lysis.

Evaluation of these patients involves a detailed history and a thorough physical examination to document localized scalene muscle tenderness and radicular phenomena. Adson's test (disappearance of the radial pulse on arm abduction and external rotation of the shoulder), said in the early literature to be indicative of TOS, is now considered relatively nonspecific. Cervical spine radiographs are obtained to identify cervical ribs. Nerve conduction velocity across the outlet and local anesthetic injection of the anterior scalene muscle are used to determine the etiology of symptoms. Angiography is recommended only if arterial occlusion or embolization is suspected. Venography is used in patients with duplex scan confirmation of thrombosis of the subclavian vein.

After the diagnosis is confirmed, nonsurgical treatments, including physical therapy and Botox injection of the anterior scalene muscle, are attempted in patients with neurogenic TOS. If symptoms persist, surgical decompression of the outlet may be warranted. The most commonly used procedure is resection of the first thoracic rib, removal of any cervical ribs, and division of the anterior scalene muscle. Patients with TOS without a cervical rib can have either a transaxillary approach with first rib resection or supraclavicular anterior scalenectomy for decompression of the thoracic outlet. Patients with vasculogenic TOS (artery or vein) require a thrombolysis of clot, followed by decompression of the thoracic inlet and occasionally surgical repair of the affected artery or vein.

Lymphatic Disorders

The lymphatic system serves a number of functions, including the return of proteins and extracellular fluid that are lost from the capillary circulation, and the removal of bacteria and foreign materials from the extracellular space. Lymphedema occurs when transcapillary fluid flux into the extracellular space exceeds the capacity of lymph transport to return that fluid to the circulation. In these situations, protein-rich fluid accumulates in the limb and relative stasis of the fluid ensues.

Primary lymphedema is classified as either congenital lymphedema (present at birth), lymphedema praecox (usually starting at 10 to 15 years of age), or lymphedema tarda (starting after 35 years of age). The lymphangiographic appearance further divides primary lymphedema into hyperplasia, in which numerous dilated lymphatic vessels are present, and hypoplasia, in which lymphatics are few in number and small in caliber. Secondary or acquired lymphedema occurs after recurrent infection, radiation, surgical excision, or neoplastic invasion of regional lymph nodes.

Patients with lymphedema usually have diffuse painless enlargement of the extremities. Elevation of the extremity is often of little help, as elevated venous pressures are not usually a major factor in the accumulation of fluid. Similarly, diuretics are often of little benefit. With time, the soft "pitting" edema becomes "woody" as progressive fibrosis of the connective tissue occurs. Superimposed infection (cellulitis) of the extremity will accelerate the fibrotic process and exacerbate lymphedema.

Treatment includes both medical and surgical management, neither of which can cure the process. The use of high-pressure support hosiery, avoidance of prolonged standing, lymphatic massage, sequential compression devices, and meticulous foot care to minimize infection are the primary medical therapies. If infection develops, erythema and lymphangitis may ensue. This should be treated aggressively with antibiotics, elevation, and bed rest. Patients with long-standing acquired lymphedema are at an increased risk of lymphangiosarcoma and should be followed closely with biopsy of any suspicious changes.

Surgical intervention is considered only if medical management fails to adequately control symptoms. Surgical approaches fall into two categories: reconstruction of the lymphatic drainage (lymphangioplasty) and excision of varying amounts of subcutaneous tissue and skin. Unfortunately, the results of surgery are often disappointing and should be reserved for patients with extensive edema who have failed medical therapy and are in such distress from the lymphedema that amputation is a viable consideration.

SUGGESTED READINGS

Cronenwett JL, Johnston KW. *Rutherford's Vascular Surgery*. 8th ed. Philadelphia, PA: Elsevier-Saunders; 2014.

Stanley JC, Veith FJ, Wakefield TW. *Current Therapy in Vascular and Endovascular Surgery*. 5th ed. Philadelphia, PA: Elsevier-Saunders; 2014.

Sample Questions

Questions

Choose the best answer for each question.

1. A 68-year-old man comes to the office because he noted a pulsatile bulge in his abdomen for the past 2 years, and it is becoming more prominent. He has a remote history of MI, and his only risk factors are one pack per day of smoking and hypertension, controlled with a diuretic. His physical exam is normal except for a pulsatile, nontender mass above his umbilicus, which measures 7 cm. What is the best initial test for this patient?
 - A. CT scan with contrast of the abdomen and pelvis
 - B. MRI/MRA of the abdomen and pelvis
 - C. Duplex ultrasound of the abdomen
 - D. Arteriogram
 - E. Plain film of the abdomen
2. A 70-year-old woman responds to an advertisement for cardiovascular screening, which includes an ABI, an EKG, an ultrasound for AAA, and a carotid duplex ultrasound. She is told that she has a stenosis in her left carotid artery of 50% to 70%, and no significant stenosis in the right carotid bulb. What should your recommendation to her be?
 - A. Carotid endarterectomy (CEA)
 - B. Carotid angiogram

- C. Carotid stent
 - D. High-dose aspirin
 - E. Repeat carotid duplex ultrasound
3. A 50-year-old type I diabetic woman has developed an ulcer that penetrates into the fat on the plantar aspect of the left foot, under the ball of her big toe. She has foot swelling so pulses are not palpable, but she has good capillary refill in the toes. The ulcer is not painful and is not clinically infected. What is the next best step for this problem?
- A. Big toe amputation
 - B. IV antibiotics
 - C. Measure ABI and toe pressures
 - D. Angiography
 - E. Non-weight bearing and continued observation
4. A 55-year-old man has degenerative hip disease and must undergo a total hip replacement. His body mass index is 36.3. He is otherwise healthy and has never had an episode of deep venous thrombosis. The most appropriate DVT prophylaxis for him is
- A. support hose intra-and post-op.
 - B. sequential compression intra-and post-op.
 - C. venacaval filter.
 - D. aspirin pre-and post-op.
 - E. low-molecular weight heparin pre-and post-op.
5. A 35-year-old woman comes to the office because of an ulcer on the skin of her left ankle. She developed pigmentation in her left medial ankle several years ago and then developed a superficial, painless ulcer in the center of the pigmented area 2 months ago. She had been in excellent health prior to that. She works as a schoolteacher and is on her feet most of the day. She has been unable to heal it with local wound care and comes to see you for treatment. Which of the following diagnostic tests would be most useful?
- A. ABI
 - B. Wound culture
 - C. Labs tests for autoimmune disease
 - D. Venous duplex ultrasound
 - E. Ulcer biopsy

Answers and Explanations

1. Answer: A

All of the tests offered will diagnose an aneurysm; an astute clinician needs to determine the most cost effective of available tests. The diagnosis of aneurysm, based on a large AAA by physical exam, is not in doubt, so the key to management is selecting the one test that can size the aneurysm, determine the

anatomy, determine whether he is a candidate for an endovascular graft, and allow for pre-op planning. Only a CTA provides all of this information. An ultrasound is the best and most cost-effective test for screening, which is not necessary in this situation because his aneurysm has already been diagnosed. MRI/MRA can show most aspects for planning, except for assessing the aortic wall for calcium, which can help determine whether he is a candidate for an endograft. Arteriography has been replaced by CTA, because an arteriogram does not show the aortic wall or thrombus in the aneurysm sac, which is important for procedural planning. A plain film can assess for the presence and size of an aneurysm, but does not allow for procedural planning. For more information on this topic, please see the section on Clinical Presentations of Aneurysms.

2. Answer: E

Carotid stenosis is often found by screening studies but must be confirmed by another diagnostic test before treatment. Of the options available, only repeat duplex ultrasound is a low-risk diagnostic test. When a screening study is abnormal, confirmation of the findings with a repeat full-length study is often the best approach to confirm the findings. An angiogram carries a risk of stroke and has little additional information that cannot be obtained with an MR angiogram or CTA. The decision for treatment in an asymptomatic patient should be preceded by risk factor modification with low-dose antiplatelet therapy, statins, and β -blockers. Carotid stent is not approved in asymptomatic patients and CEA should not be performed in asymptomatic women until their stenosis becomes >80%. For more information on this topic, please see the section on Treatment under the heading Cerebrovascular Insufficiency.

3. Answer: C

This patient has a mal perforans ulcer, which is a neuropathic ulcer on the ball of the foot caused by changes in the motor, sensory, and autonomic nerves in the extremity. The absence of ulcer pain, in itself, tells you that she has a severe peripheral neuropathy. She is at risk for a major amputation unless she has adequate blood supply to heal, good local wound care with offloading of the ulcer, and then good footwear once the ulcer is healed. The presence of blood supply is critical to preventing amputation, and physical exam is not accurate for assessing perfusion, so she needs noninvasive testing, including an ABI, toe pressures, and assessment of tissue perfusion around the ulcer. If she has a significant pressure deficit in the foot, then an angioplasty or bypass is needed to provide enough blood supply to heal the ulcer. Amputation and IV antibiotics will not be effective if there is inadequate blood supply. For more information on this topic, please see the section on Evaluation.

4. Answer: E

This patient represents a high risk for post-op DVT because of his risk factor of obesity and the procedure that he is undergoing, total hip arthroplasty. Orthopedic procedures carry one of the highest risks of DVT because of the relationship between the procedure and the deep veins and the post-op immobilization often required. Of the options presented, only low-molecular weight heparin has been demonstrated to prevent DVT in high-risk patients. Support hose are used primarily in low-risk patients. Sequential compression is useful for all patients pre-and post-op but is not as successful in preventing DVT in high-risk procedures. A venacaval filter does not prevent DVT; it merely protects the patient

from DVT progressing to pulmonary embolism. Aspirin is more effective for the prevention of arterial thrombosis and has minimal effect on preventing DVT. For more information on this topic, please see the section on Prophylaxis.

5. Answer: D

On the basis of the location and description, as well as the age and absence of significant other medical problems, this patient has chronic venous insufficiency. The pigmentation represents lipodermatosclerosis, and the venous ulcer may be caused by reflux in the superficial, perforator, and deep venous systems. An ABI is unlikely to be helpful in a woman at her age, with the ulcer in its current location. Wound cultures are helpful occasionally in the management of venous ulcers, but not to diagnose them, and the location and age make both serum autoimmune disease tests and biopsies unlikely to make the diagnosis. For more information on this topic, please see the section on Diagnosis under the heading Chronic Venous Insufficiency.

Otolaryngology: Diseases of the Head and Neck

Gerald S. Berke, Zafar Sayed, and Andrew M. Vahabzadeh-Hagh

Otolaryngology is the study of organ systems connected by the upper aerodigestive tract: the ear, vestibular system, cranial nerves, nose, paranasal sinuses, oral cavity, pharynx, larynx, esophagus, neck, and salivary and thyroid glands. These regions are critical for human interaction and communication, as well as functions rudimentary to sustain life (i.e., breathing and eating).

The disorders discussed in this chapter have a great impact on the cost of health care and quality of life. More than 60% of all primary care visits for childhood illness and >50% of all adult primary care visits are for disorders of the ear, nose, and throat. Rhinosinusitis has the greatest financial impact to the economy of the United States through loss of job productivity and health care costs. Among the most common operations performed in the United States are tonsillectomy and/or adenoidectomy as well as myringotomy with tympanostomy tube placement.

THE EAR, THE VESTIBULAR SYSTEM, AND THE FACIAL NERVE

Anatomy

The ear is divided into the external, middle, and inner ear (Figure 27-1). The external ear includes the auricle, which has a cartilaginous framework, and the external auditory canal, which is cartilaginous in one-third of its lateral aspect and bony in two-thirds of its medial aspect. The skin of the cartilaginous external canal contains hair follicles and the cerumen glands.

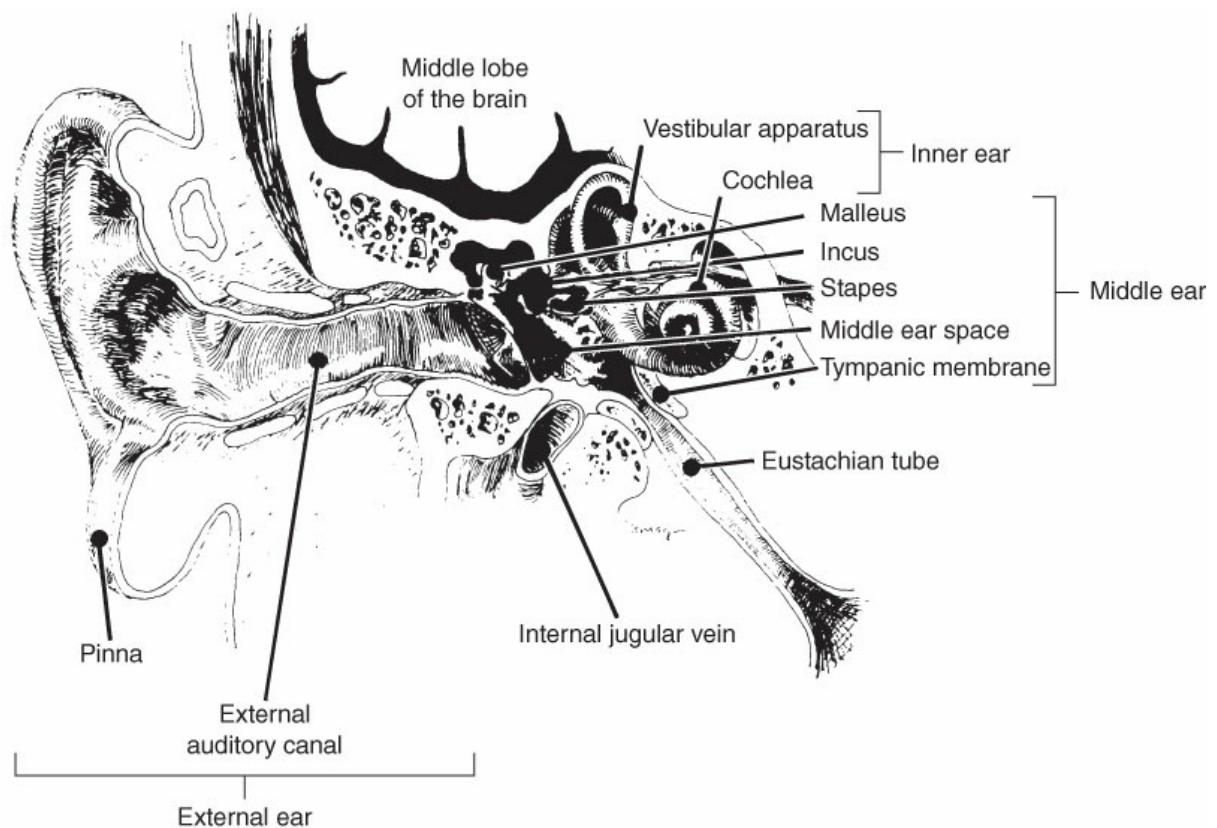

Figure 27-1 Cross-section of the ear. (From Lawrence PF. *Essentials of Surgical Specialties*. 3rd ed. Philadelphia, PA: Lippincott Williams & Wilkins; 2007.)

The middle ear is an air-containing space consisting of the eustachian tube, the tympanic membrane (ear drum), the ossicular chain (malleus, incus, and stapes bones), and the stapedius and tensor tympani muscles. The middle ear communicates with the mastoid cavity of the temporal bone (collections of air-containing sinusoids).

The inner ear consists of the cochlea, the semicircular canals, and the internal auditory canal. The inner ear is divided into the auditory and vestibular systems. Three types of sensory organ transducers are found in the inner ear: the organ of Corti (Figure 27-2), located in the cochlea; the macula, located in the utricle and saccule; and the crista, located in the semicircular canals.

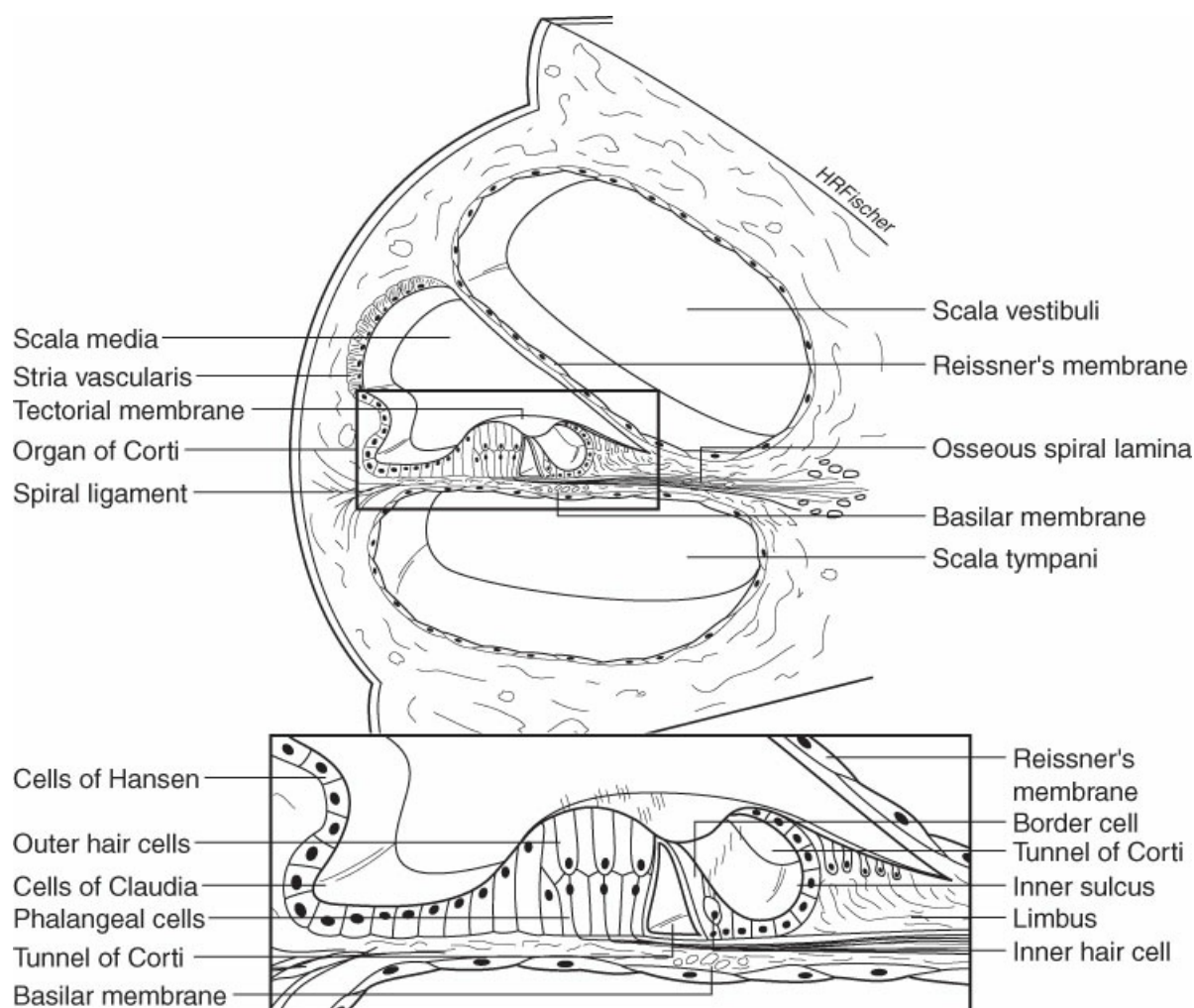

Figure 27-2 Cross-section of the cochlea showing the organ of Corti. (From Lawrence PF. *Essentials of Surgical Specialties*. 3rd ed. Philadelphia, PA: Lippincott Williams & Wilkins; 2007.)

The internal auditory canal, located on the posteromedial aspect of the temporal bone, houses cranial nerves VII (innervates the muscles of facial expression) and VIII (innervates the vestibular and cochlear portions of the inner ear). It also houses the nervus intermedius, which carries taste fibers from the tongue and parasympathetic secretomotor fibers from the brain stem to the sublingual, submandibular, and mucosal glands of the nose and palate and to the lacrimal glands. The facial nerve lies anterosuperior to the vestibular and auditory portion of the eighth cranial nerve in the internal auditory canal. It runs from the pons in the brain stem through the middle ear cavity and the mastoid, arising from the stylomastoid foramen. It innervates the stapedius, postauricular, and posterior belly of the digastric muscles. Its extratemporal component travels through the parotid gland to innervate the muscles of facial expression (Figure 27-3).

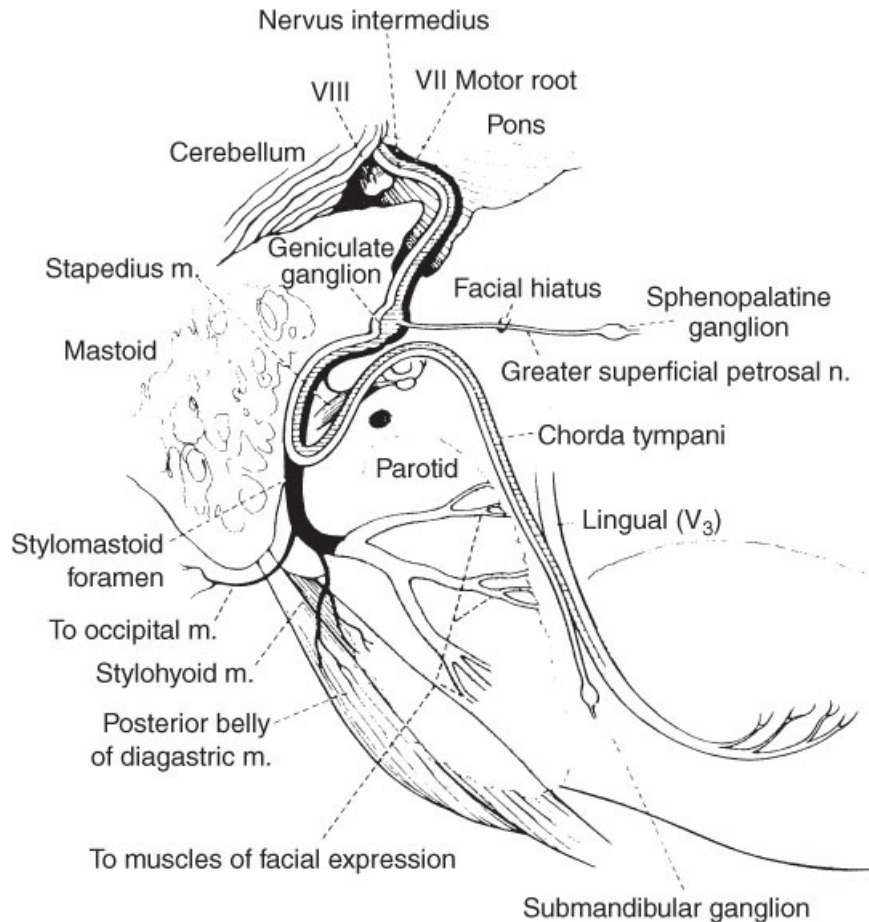

Figure 27-3 Anatomy of the facial nerve. (From Lawrence PF. *Essentials of Surgical Specialties*. 3rd ed. Philadelphia, PA: Lippincott Williams & Wilkins; 2007.)

Physiology

The adnexal and ceruminous structures of the outer portion of the external auditory canal produce a waxy material that serves as a lubricant for the skin, a trap for foreign particles, and a protective acidic barrier against microorganisms.

The eardrum and the ossicular chain are responsible for conducting and amplifying the vibration of sound waves from the external auditory canal to the inner ear through the oval window via the stapes footplate.

Under normal conditions, the air-containing space of the middle ear is periodically inflated when swallowing or chewing; this momentarily opens the eustachian tube, which is normally closed, and allows pressure equalization. The eustachian tube opens by the synergistic action of the tensor veli palatini (innervated by the third division of the trigeminal nerve) and levator veli palatini (innervated by vagus) muscles. Failure of the middle ear space to remain properly inflated with air may result in the accumulation of secretory fluids (effusion), affecting compliance of the tympanic membrane and the ossicles; this change in compliance may result in a conductive hearing loss.

The inner ear houses three sensory organs (organ of Corti, macula, and crista) that contain hair cell transducers responsible for converting mechanical energy (vibratory, rotational, gravitational) into electrical energy.

Vibratory energy (sound pressure), producing movement of the stapes footplate, causes the propagation of complex waves traveling through the inner ear fluid in the cochlea, which in turn causes the basilar membrane to move up and down. The movement of the basilar membrane with respect to the overlying gelatinous tectorial membrane causes a shearing action, bending the stereocilia at the apical ends of the hair cells. This mechanical deformation triggers electrical energy in the form of nerve impulses emanating from the hair cells. This energy is transmitted to the central nervous system (CNS) through the auditory nerve, ultimately producing the sensation of sound. Hair cells maintain a tonotopic organization along the basilar membrane, so that displacement by waves near the stapes (base of the cochlea) results in high-frequency perception, and waves at the other end (apex) result in low-frequency perception (Figure 27-4).

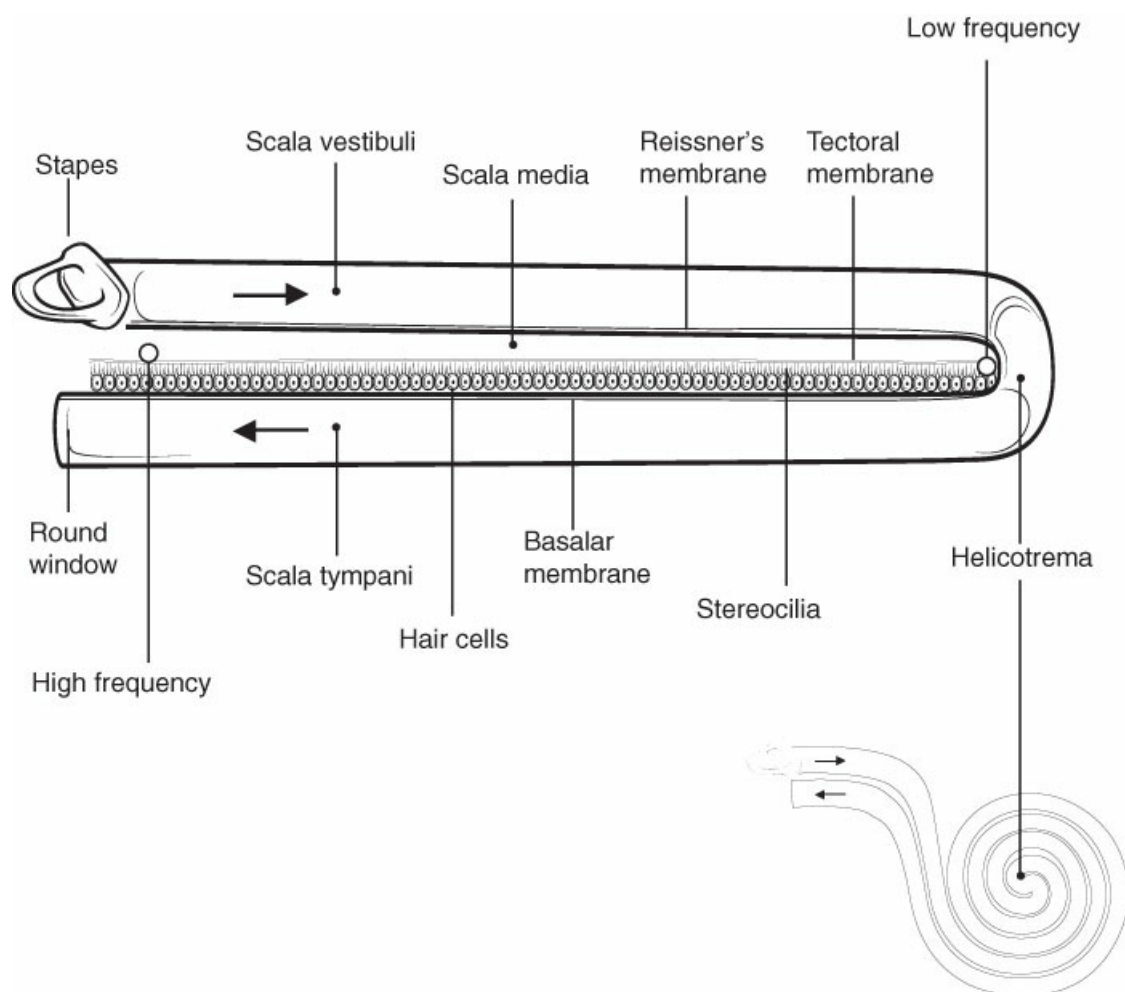

Figure 27-4 Schematic representation of the cochlea unwound. The *arrows* represent the initial fluid shifts as the stapes vibrates. Notice the tonotopic organization of hair cells. High-frequency sounds stimulate the hair cells near the stapes. Low-frequency sounds stimulate hair cells near the apex or helicotrema. (From Lawrence PF. *Essentials of Surgical Specialties*. 3rd ed. Philadelphia, PA: Lippincott Williams & Wilkins; 2007.)

Rotational acceleration of the head is interpreted by the semicircular canals, whereas linear acceleration is perceived by the macula of the utricle and saccule. Hair cells are the basic element that transduces the mechanical forces to nerve action potentials in both systems, but their complex organization is different. Energy caused by rotation of the head produces shifts in the fluid of the semicircular canal; these fluid shifts

jiggle the gelatinous-like cupulae (within which hair cell cilia are embedded). This motion causes a temporary deformation of the cilia, resulting in stimulation of the hair cells. Energy from gravity or changes in linear acceleration produces movement of the utricular stone-like otoconia, resulting in temporary deformation of the cilia-like projections of the hair cells. These mechanical deformations trigger electrical energy in the form of nerve impulses emanating from the hair cells. This energy is transmitted through the superior and inferior vestibular nerves, ultimately producing the sensation of either rotation or acceleration.

Vestibular input is but one of three systems (i.e., vestibular, ocular, proprioceptive) on which the body depends to maintain orientation in space. Under many circumstances one may be able to maintain relatively normal orientation without simultaneous input from all three systems; however, denying visual input (eyes closed) or proprioceptive input (weightlessness) to vestibulopathic patients may significantly reduce a person's ability to orient.

Vertigo is an interesting sensory phenomenon associated with the important relation between the input of the left and right vestibular systems into the CNS. If vestibular input is not symmetrical, it will result in discordant output, manifesting as vertigo, which is akin to a sensation of rotating in space. Vertigo is a hallucination of motion when objective motion does not exist. Because of the vestibular-ocular tracts, this fictitious motion produces a number of saccadic ocular tracking motions irrespective of visual input, referred to as "nystagmus." This type of asymmetrical input may occur whenever an insult occurs to one rather than both inner ears such as in vestibular neuritis. However, with time, the vestibular system, unlike the auditory system, is frequently able to compensate for asymmetrical input.

The facial nerve is the motor nerve for muscles of facial expression. When nerve dysfunction exists, paralysis of these muscles occurs; however, depending on the site of the paralyzing lesion, other dysfunctions may also be present, including loss of lacrimal secretions, contraction of the stapedial muscle, necessary for the stapedial reflex, loss of submandibular or nasal secretions or both, loss of sensation in the floor of the mouth, and loss of gustation by the anterior tongue (Figure 27-5).

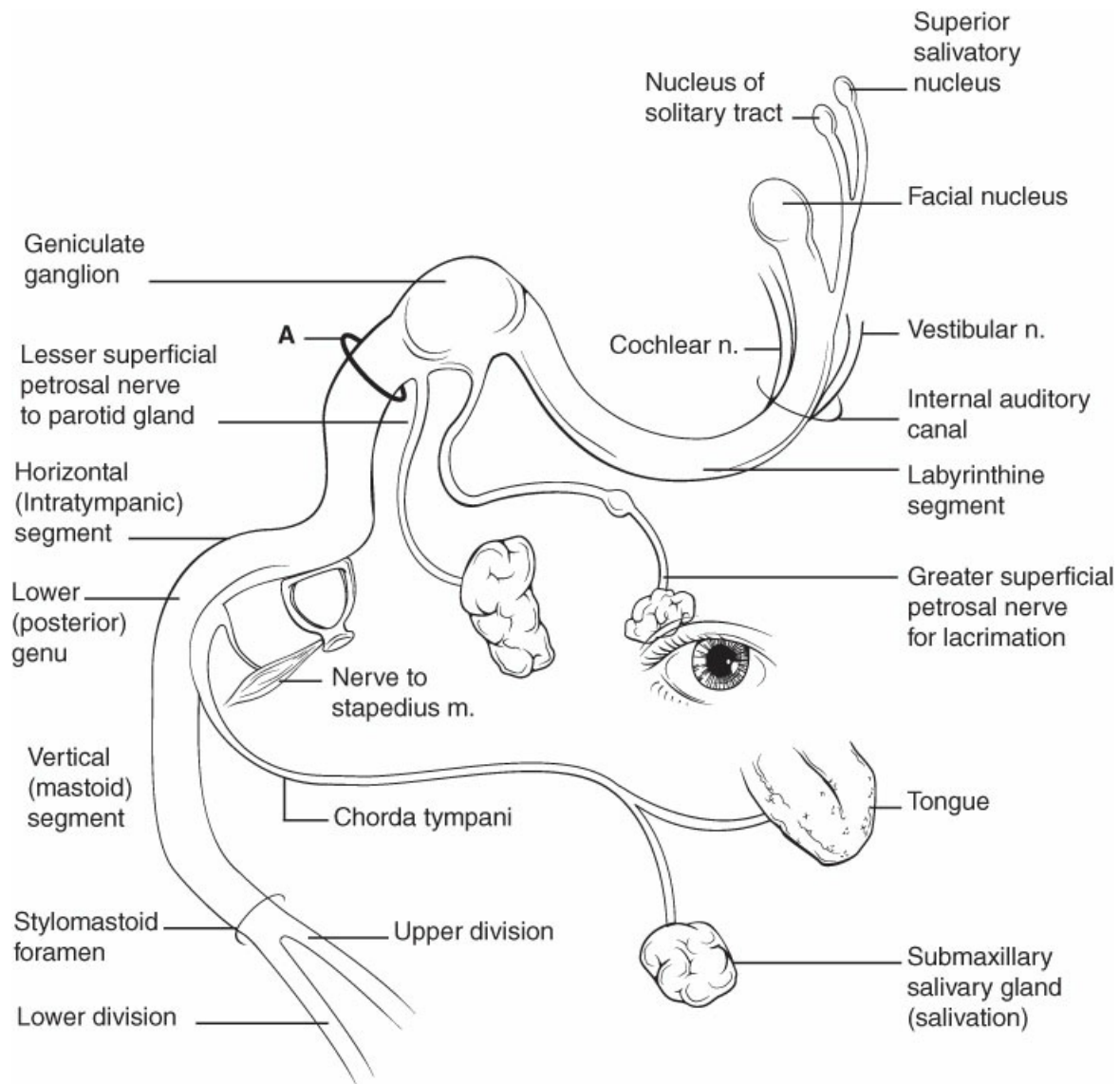

Figure 27-5 Schematic diagram of the facial nerve. Notice how damage to the nerve at site **A** would result in loss of function distal to the lesion, but lacrimation and parotid salivation would be preserved. (From Lawrence PF. *Essentials of Surgical Specialties*. 3rd ed. Philadelphia, PA: Lippincott Williams & Wilkins; 2007.)

If a facial nerve injury is severe, requiring significant regeneration, it is unlikely that normal anatomy will be reduplicated because not all nerve connections will reestablish. Aberrant reinnervation may result in very noticeable unintentional simultaneous contraction of multiple facial muscles (synkinesis).

Physical Examination

Examination of the ear begins with observation of the auricle. The examiner looks at its shape, the condition of the skin and surrounding area.

The external auditory canal is examined by using an otoscope and the largest speculum that can fit in the ear. Pulling the pinna up and slightly away from the scalp straightens the external canal for easier otoscope manipulation. The external auditory canal is observed for evidence of obstruction, otorrhea, or integumentary

abnormality.

The eardrum, or tympanic membrane, should be evaluated for deviation from its normal translucent appearance (Figure 27-6). Often, one can see portions of the ossicular chain (malleus, incus, stapes bones) through the tympanic membrane. The eardrum should be evaluated for thickness, opacification, inflammation, and abnormal deposits (e.g., calcium). The presence of any unusually thin spots (monomer) should be determined. Perforations larger than 1 mm are quite easily seen but are often mistaken for the retraction pocket commonly seen in the ears of patients with chronic eustachian tube dysfunction. The eardrum should also be observed for any evidence of middle ear fluid, which may cause a loss of translucency and a speckled light reflex on the eardrum, or may appear as air–fluid levels with bubbles in the middle air space. A pneumatic otoscope with a speculum large enough to completely occlude the ear canal is used to apply negative and positive pressure to the tympanic membrane to determine its freedom of movement, thus evaluating middle ear compliance.

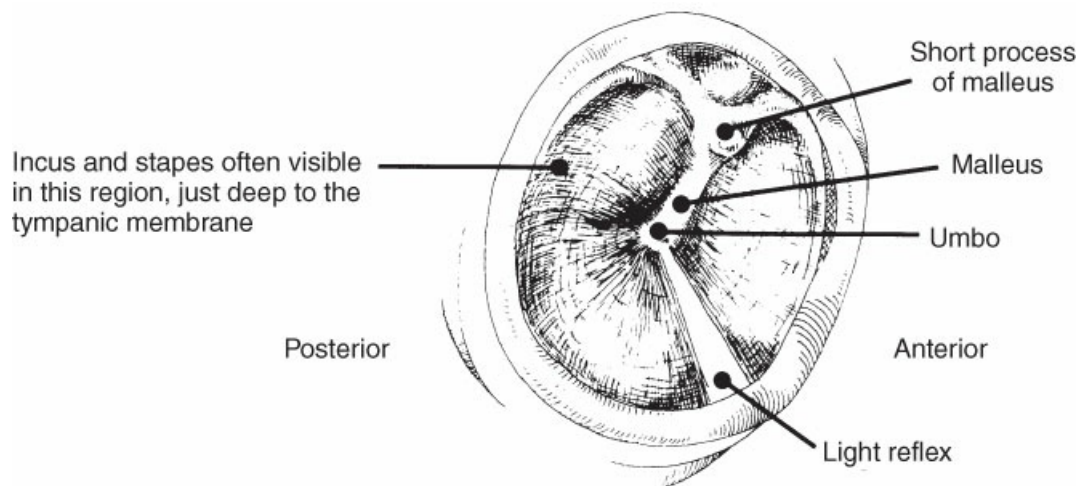

Figure 27-6 The tympanic membrane landmarks. (From Lawrence PF. *Essentials of Surgical Specialties*. 3rd ed. Philadelphia, PA: Lippincott Williams & Wilkins; 2007.)

During the course of the history and physical examination, the patient's hearing can be grossly assessed by determining whether the patient is able to understand normal conversational speech, which is at 55 dB and involves frequencies from 500 to 3,000 Hz.

In addition to a standard cranial nerve examination, patients with vestibular complaints should undergo further neurologic examination. The patient is observed for spontaneous or induced nystagmus with position changes. Because disorientation complaints may result from dysfunction of vestibular, ocular, or proprioceptive systems, Romberg testing attempts to “sort out” the cause by removing ocular influence. The Romberg test involves measuring a patient's ability to remain oriented in a standing position with eyes closed. Cerebellar testing (finger to nose, alternating hand test) is also helpful.

Evaluation

Hearing Loss

Although mixed hearing losses exist, the most common hearing losses are fairly pure (i.e., either conductive or

sensorineural). Making this distinction and determining whether both ears are symmetrically affected are very important in simplifying the differential diagnosis. Table 27-1 categorizes some of the causes of hearing loss as they relate to the inner, middle, or outer ear.

TABLE 27-1 Etiologies of Conductive and Sensorineural Hearing Loss	
Conductive Hearing Loss	Sensorineural Hearing Loss
External auditory canal obstruction Cerumen impaction Swelling from severe external otitis Congenital stenosis or atresia Noise-induced hearing loss Meningitis Acquired stenosis Neoplasm	Cochlear pathology Presbycusis Ototoxicity Temporal bone trauma Ménière's disease Viral labyrinthitis Viral labyrinthitis Retrocochlear pathology
Middle ear pathology Otitis media Tympanic perforation Unclear etiology Otosclerosis Ossicular trauma	Acoustic neuroma and other inner-ear or skull-base neoplasms Sudden sensorineural hearing loss

As the term *conductive hearing loss* suggests, patients with this loss have inadequate means of properly conducting sound to the inner ear. This could be produced by any disorder related to the external auditory canal, tympanic membrane, middle ear space, or ossicles. This defect produces a loss of amplification, which is often described as “muffled hearing.”

The most common complaint of the patient with bilateral sensorineural hearing loss is difficulty hearing and understanding in large gatherings. Patients with sensorineural hearing loss generally have a distaste for loud music and loud conversation, which add further distortion and discomfort to their already ailing ears. Unilateral hearing loss commonly implies a local cause rather than a diffuse, systemic cause. The clinician must always be concerned about asymmetrical disease in symmetrical organs and rule out a neoplastic process.

Tuning fork tests help the clinician differentiate between conductive and sensorineural hearing loss. These tests are most helpful when the hearing loss is purely conductive or sensorineural, and unilateral. The Weber test is performed with a vibrating 512-Hz tuning fork, placed centrally on the forehead, bony nasal dorsum, or on the maxillary teeth. The patient is asked whether the sound is heard better in one ear or in the center of the head. If the patient hears the sound better in one ear, either a greater sensorineural hearing loss exists in the contralateral ear or a conductive loss is present in the ipsilateral ear. A conductive loss masks background sounds, resulting in enhanced body and skull sounds. In the Rinne test, the patient is asked to determine

whether the tuning fork is heard louder when it is placed on the mastoid bone or when it is held approximately 2 cm from the external canal. A patient with normal hearing or with sensorineural hearing loss will hear the tuning fork better when it is placed adjacent to the ear canal, air conduction. A patient with a significant conductive loss will hear the tuning fork better when it is placed on the mastoid bone, because air-conducted sounds are masked and skull sounds are enhanced.

Pure-tone audiometry qualifies hearing loss according to frequencies, allocating and measuring the amount of loss according to sensorineural and conductive mechanisms. It does not assess speech recognition or discrimination. Pure-tone audiometry is performed by presenting a series of variable-intensity tone pips (“beeps”) via earphones at six or more frequencies (250, 500, 1,000, 2,000, 4,000, and 8,000 Hz), to which the patient volunteers a response. The threshold is the lowest intensity of stimulus that the patient is able to hear. The zero-dB line on the audiogram is considered normal, and the patient’s hearing levels are recorded as dB above or below the zero-dB point along each of the six frequencies.

A hearing threshold of 0 to 20 dB represents normal hearing; 25 to 40 dB, a mild loss; 40 to 70 dB, a moderate loss; 70 to 90 dB, a severe loss; and >90 dB, a profound loss. Sensorineural hearing loss is determined by obtaining bone conduction thresholds. The tone pips (“beeps”) are delivered to the cochlea by placing a sound-generating device on the mastoid bone bypassing the external and middle ear. Conductive hearing loss thresholds are measured by first delivering the “beeps” through the air via earphones. Sound stimuli delivered in this way must traverse the outer, middle, and inner ear to be heard, thus giving a set of air-conducted scores for each ear. These air-conducted scores are then compared with bone-conducted scores. If the scores match, no conductive hearing loss exists; if the air scores are worse than the bone scores (resulting in an “air–bone gap”), a conductive hearing loss equaling the size of the air–bone gap is present (Figure 27-7). The size of the air–bone gap can help predict the site of disruption.





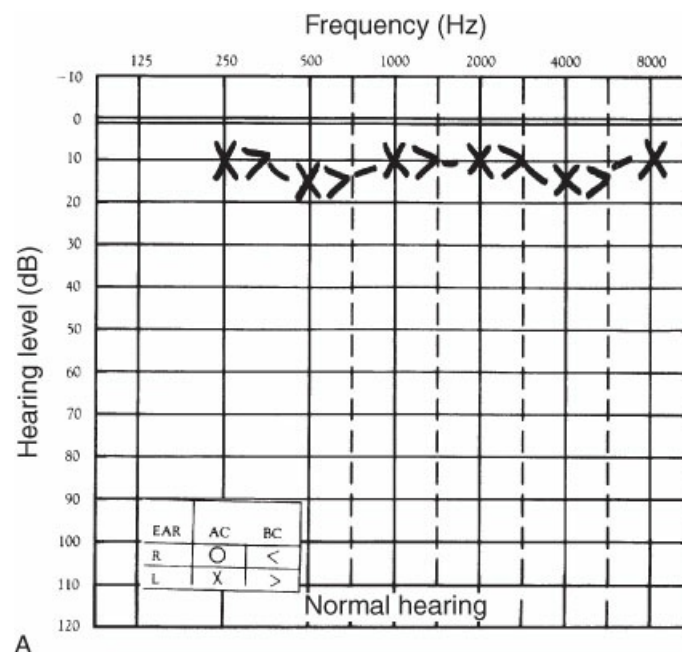

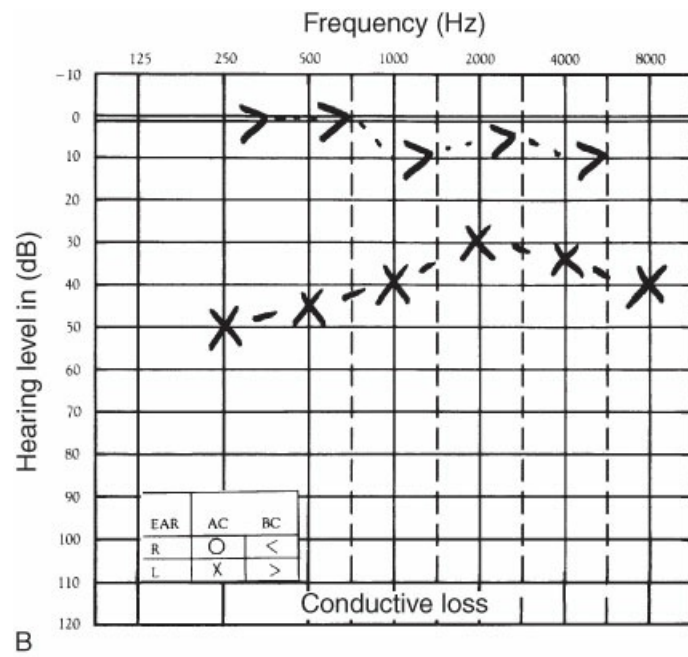

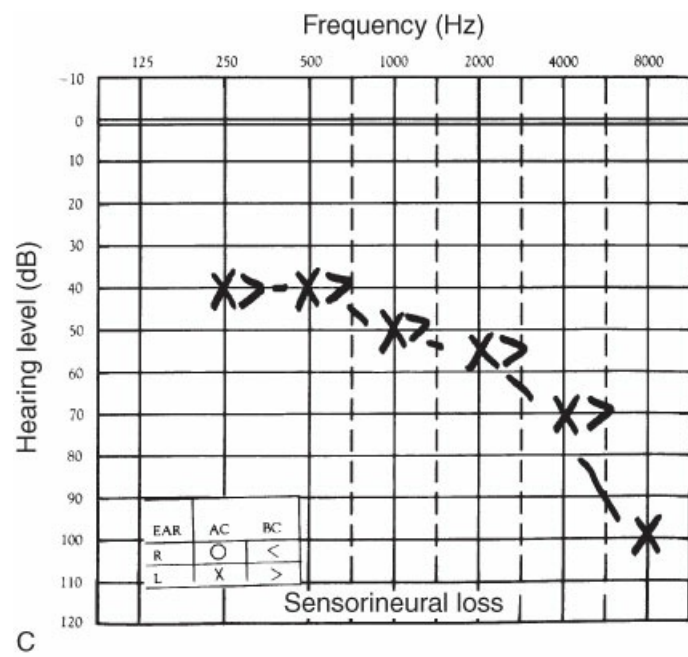

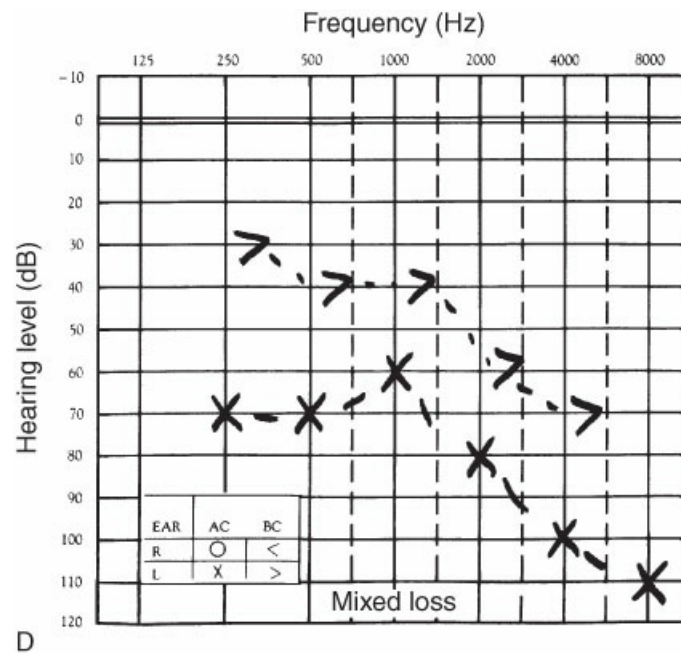

Figure 27-7 Examples of pure-tone audiograms of the left ear only. **A**, Normal hearing (normal air scores = normal bone scores). **B**, Conductive hearing loss (abnormal air scores and normal bone scores, indicating an air–bone gap). **C**, Sensorineural hearing loss (abnormal air scores = abnormal bone scores). **D**, Mixed or combined sensorineural and conductive hearing loss (abnormal air scores are worse than abnormal bone scores, indicating a conductive hearing loss [note air–bone gap] superimposed on a sensorineural hearing loss). Lower limits of normal hearing are about 20 dB. AC, air conduction; BC, bone conduction; L, left; R, right. (From Lawrence PF. *Essentials of Surgical Specialties*. 3rd ed. Philadelphia, PA: Lippincott Williams & Wilkins; 2007.)

The speech reception threshold (SRT) probably correlates best with one of the most important communication skills: understanding spoken words. The patient is presented with a series of two-syllable words. The SRT is the measure of the lowest dB hearing level at which the patient can successfully repeat these words 50% of the time. The speech discrimination or word recognition score is the percentage of phonetically balanced monosyllabic words the patient can successfully repeat when they are presented at 20 to 40 dB above the SRT. Pathology of the cochlea, auditory nerve, or CNS causes perceptual distortion impairing speech discrimination.

With electrophysiologic audiometry, the audiologist must interpret an involuntary or reflexive physiologic response. One of the most useful electrophysiologic tests, the **brain stem auditory evoked response test**, also known as the **auditory brain stem response test**, measures the electroencephalographic responses to sound stimuli. Another useful electrophysiologic test is the **evoked otoacoustic emissions (EOAEs) test**. EOAEs are sounds emitted by the cochlea in response to acoustic stimulation. The hearing of neonates, young children, and patients who are comatose, mentally retarded, or otherwise unreliable is assessed with these techniques, because no volitional response is required.

Tympanometry measures the function of the eardrum with a multichannel probe (containing a speaker, a microphone, and a transducer) that fits into the ear canal. The transducer produces pressure changes from 400 mm H₂O of negative pressure to 200 mm H₂O of positive pressure, whereas the speaker delivers low-

frequency sound. The microphone senses the amount of sound energy reflected and records it on a tracing. On the basis of the configuration of the tympanogram, inferences can be made about the function of the middle ear, the presence or absence of fluid, and the presence of a perforation (Figure 27-8).

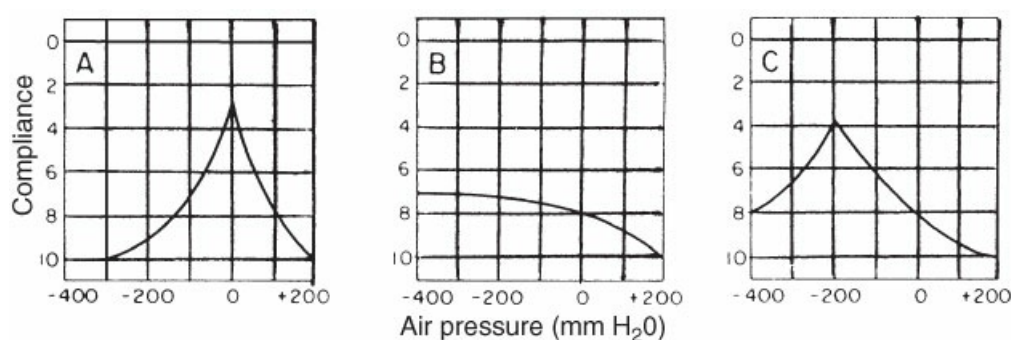

Figure 27-8 Typical patterns obtained with tympanometry. **A**, Peak efficiency occurs with no pressure manipulation. **B**, Often referred to as a flat tympanogram; peak efficiency is not realized at any tympanic position, suggesting fluid in the middle ear (effusion), perforation of the tympanic membrane, or occlusion of the external ear canal. **C**, Peak efficiency occurs only when the position of the tympanic membrane is manipulated outward, suggesting that its resting position is retracted, as would be seen with negative pressure in the middle ear space caused by poor aeration. (From Lawrence PF. *Essentials of Surgical Specialties*. 3rd ed. Philadelphia, PA: Lippincott Williams & Wilkins; 2007.)

Otalgia

Most causes of earache are easy to identify; however, because of the complex sensory innervation of the ear and the temporal bone, pain from many other sources may be referred to the ear and mistaken for ear pathology. In addition to the obvious examination of the ear, the upper aerodigestive tract should be examined because pain at this site is frequently referred to the ear. Queries about exacerbating factors may be helpful. Increased otalgia on chewing, a history of temporomandibular joint (TMJ) trauma, or recent dental work point to the myofascial structures of the TMJ. Tenderness in these areas may be confirmatory in the absence of other physical findings (Table 27-2).

TABLE 27-2 Causes of Otalgia

Otogenic	Nonotogenic
External ear	Orofacial pain
Otitis externa	Temporomandibular joint disorders
Herpes zoster oticus	Dental pathology
Neoplasm	Parotitis
Middle ear and mastoid	Elongated styloid process (Eagle's syndrome)
Otitis media	Visceral
Mastoiditis	Pharyngotonsillitis
Neoplasm	Tumors of the hypopharynx, larynx, esophagus

Tinnitus

Tinnitus is “ringing” or some other perceived noise in the ears. It usually occurs in the absence of an objective acoustic stimulus from the outside environment. The very nature of the sound is key to making a diagnosis. Pulsatile tinnitus is usually vascular in origin. Cochlear injury produces a continuous noise that may vary in intensity with background noise or the time of day. Unilateral tinnitus infers pathology of the cochlear end-organ or its nerve, whereas bilateral tinnitus may be from a systemic toxicity or binaural injury. When the onset is acute, other signs of labyrinthine injury (e.g., vertigo, hearing loss, or facial weakness) should be sought. Patients with tinnitus need immediate attention because they may have a pathology that is reversible with early treatment (Table 27-3). Unfortunately, no medications have as yet proved effective in treating tinnitus.

TABLE 27-3 Disorders Associated with Tinnitus

Continuous	Pulsatile
Sensorineural hearing loss	Glomus tympanicum
Ménière's disease (usually unilateral)	Glomus jugulare
Acute noise exposure (e.g., rock concert, explosion)	Dural venous sinus fistula
Systemic disease (e.g., diabetes, hypertension, thyroid disease)	Intracerebral aneurysms
Ototoxicity (e.g., aminoglycosides, cisplatin, salicylates)	Arteriovenous malformations
Acoustic neuroma (unilateral)	Atherosclerotic disease
Viral labyrinthitis	Hydrocephalus
Bacterial labyrinthitis	

Otorrhea

Drainage from the ear can be of many different consistencies. Thin, watery, yellow-to-clear fluid may be nothing more than bath water mixing with cerumen if the examination reveals normal ear structures. However, when trauma has occurred, a cerebrospinal fluid (CSF) fistula must be considered. A mucoid and purulent discharge from the ear implies infection. Carefully cleaning the ear may reveal a long-standing perforation, an acutely inflamed tympanic membrane and middle ear, or evidence of squamous debris and retraction consistent with otitis media. Bloody discharge may be part of an infectious process, but trauma and neoplasm must also be considered. High-resolution computed tomography (CT) scans of the temporal bone will provide evidence of bony destruction; however, the usefulness of these scans is limited because the discharge will appear with the same density as soft-tissue defects (e.g., polyp, **cholesteatoma**, tumor).

Vertigo

Dizziness is a common symptom but is usually not otologic in origin. Spinning or whirling vertigo, on the contrary, such as is felt immediately after being spun around or with the nausea of motion sickness, should be distinguished from “light-headedness.” Cardiac history, symptoms or findings of orthostatic hypotension,

changes in blood pressure medications, or a past history of cerebrovascular accident may point to decreased blood flow in the vertebrobasilar system. Complete neurologic examination may point to other CNS findings, especially those of cerebellar pathology. The presentations of these conditions may be identical to those of labyrinthine pathologies (Table 27-4).

TABLE 27-4 Basic Differential Diagnosis of Vertigo

Common	Unusual
Disequilibrium of aging	Viral or bacterial labyrinthitis
Vestibular neuronitis	Acoustic neuroma
Benign positional vertigo	Ototoxic or vestibulotoxic drugs
Benign brain stem ischemia (vasospastic, embolic, and atherosclerotic)	Degenerative neurologic disease (e.g., multiple sclerosis)
Ménière's disease	Systemic disease (e.g., diabetes, hypertension, autoimmune disease, thyroid disease)

Electronystagmography takes advantage of the predictable saccadic eye movements (nystagmus) that accompany various types of stimulation of the semicircular canal. Periorbital electrodes are used to precisely sense and record nystagmus; cooling, warming, and head rotation techniques are used to stimulate the semicircular canals. The quantitated nystagmic response can thus be used to measure the integrity of the vestibular system.

Platform posturography alters a patient's visual and proprioceptive feedback to isolate the vestibular system's singular impact on the patient's orientation abilities. In this test, the patient is harnessed inside a chamber that systematically eliminates visual feedback, thus altering the patient's visual surroundings and proprioceptive feedback by eliminating platform stability.

Clinical Presentation, Diagnosis, and Treatment

Congenital Anomalies

During embryologic development, six small hillocks of cartilage (which arise from the first and second branchial arch) eventually fuse to form the pinna. Failure to complete proper embryologic development results in the formation of cysts or sinus tracts in the pinna and the preauricular area. If these tracts become recurrently infected, they can be easily resected. More significant anomalies of the first branchial cleft and pouch may lead to marked deformities or the absence of the auricle, the external auditory canal, and the middle or inner ear structures. The most important interventions are early audiometric assessment and early placement of hearing aids, preferably within the first year of life. Later, the series of surgical reconstructions of the pinna, the external ear canal, and perhaps the middle ear can begin.

Ear Trauma

Auricular hematoma is caused by a blunt shearing injury that separates the auricular cartilage from the perichondrium, creating a space in which blood and fluid can collect. This collection of fluid eventually forms

scar tissue and results in a “cauliflower ear” deformity. This fluid must be evacuated and the skin must be compressed to the cartilage for several days to prevent its reaccumulation.

Frostbite and burns of the ear produce injury that is not fully manifested until days later. It is important to debride eschar conservatively, to keep all exposed cartilage moisturized, to avoid pressure on affected areas, and to control infection topically.

Perforations may develop from previous otitis media. Approximately 90% of traumatic tympanic perforations heal uneventfully. Those that do not heal spontaneously are usually large or have edges curled in such a way that regrowth will not occur. If healing is not evidenced within several months, a tympanoplasty using a temporalis fascia graft is indicated to close the perforation. This procedure is more successful in the absence of recurring otitis media.

Fractures of the base of the skull may traverse the temporal bone and damage the vestibular or auditory mechanisms or both. Classically, two types of fractures are described, depending on the location of the fracture in relation to the petrous portion of the temporal bone (Table 27-5): longitudinal and transverse. Longitudinal fractures are far more common, resulting in about 85% of all temporal bone fractures (Figure 27-9). Physical findings may include hemotympanum, otorrhea containing CSF and blood, hearing loss, and nystagmus. Rarely, a fracture may affect the cochlea or the facial nerve. Balance disturbances and varying degrees of hearing loss may be observed. Ossicular disruptions may need surgical repair. Significant sensorineural hearing loss rarely recovers, but the vestibular system can compensate over a period of months.

TABLE 27-5 Classification of Temporal Bone Fractures

Fracture	Force of Injury	Location of Fracture	Examination	Hearing Loss	Facial Nerve Paralysis
Longitudinal	Blow to side of head	Parallels the long axis of the petrous bone	Disrupted ear canal skin and tympanic membrane Bloody otorrhea Bruising behind ear (Battle's sign)	Usually conductive	Infrequent (~15%)
Horizontal	Blow to front or back of head	Transects the long axis of the petrous bone	Vertigo common Intact tympanic membrane Hemotympanum	Usually sensorineural May be mixed if hemotympanum present	Common (~50%)

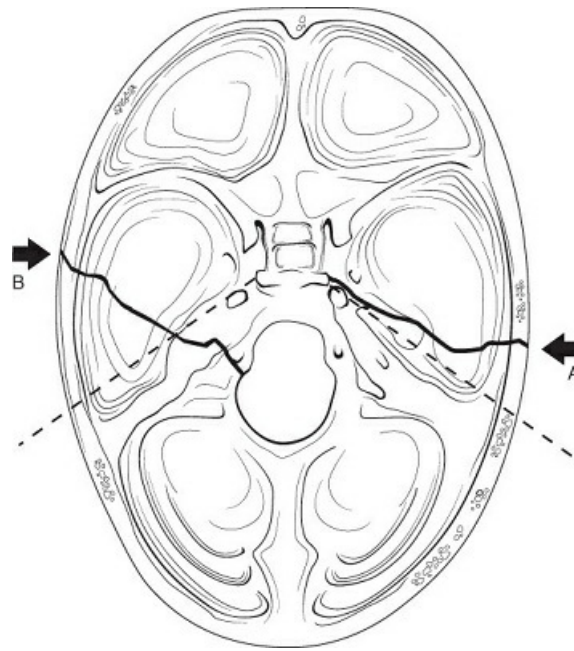

Figure 27-9 Classification of temporal bone fractures. Dotted lines represent the axis of the petrous portion of the temporal bone. Fracture A depicts a longitudinal fracture, whereas Fracture B represents a transverse fracture. (From Lawrence PF. *Essentials of Surgical Specialties*. 3rd ed. Philadelphia, PA: Lippincott Williams & Wilkins; 2007.)

Otitis Externa

The skin of the auricle and the external auditory canal is subject to most of the common dermatologic diseases and to some that are unique to the external ear. The most common infectious disease is otitis externa, which can be localized or diffuse. Localized otitis externa (folliculitis of the external auditory canal) may be caused by trauma (commonly from a fingernail or a hairpin). It produces pain out of proportion to findings on physical examination, which may range from a small red spot to a fluctuant swelling. The patient will complain of extreme pain when the ear is moved or the area is touched. Treatment involves antistaphylococcal antibiotics, drainage, or both.

The term *otitis externa* usually refers to a diffuse process that involves the entire external auditory canal. It is also known as “swimmer’s ear” because moisture remaining in the external canal after swimming or showering may lead to this infection. Trauma to the delicate skin of the canal or exposure to purulent middle ear discharge through a perforation may initiate otitis externa. The most common causative agent is *Pseudomonas*, but *Klebsiella*, *Streptococcus*, and *Staphylococcus* are also frequently implicated. Fungus may appear, but usually as a secondary growth on desquamated epithelium. Findings range from minimal inflammation and tenderness to complete closure of the ear canal, with surrounding cellulitis and adenopathy.

Management involves removing debris from the external auditory canal, so that topical ear solutions effective against *Pseudomonas*, *Staphylococcus*, *Candida*, and *Aspergillus* may reach the site of the infection. If the ear canal is so swollen that ear drops cannot be instilled, a small wick is placed into the external auditory canal. With the wick in place, the patient is instructed to use ear drops 2 to 4 times daily for several days. During the course of management, debris should be frequently removed from the patient’s ear canal. If there is a marked cellulitis or inflammation involving the auricle and the tissues around the ear, systemic antibiotics and steroids

are generally effective. Some patients may require hospitalization for treatment with intravenous antibiotics. Pain is a very significant part of the complex of symptoms and narcotic analgesia is often required.

Necrotizing otitis externa, once called “malignant otitis externa,” is an osteomyelitis of the temporal bone and skull base. The most common offending organism is *Pseudomonas aeruginosa*, but *Proteus* and *Klebsiella* may also be involved. Mortality is high. Patients at risk are those with simple otitis externa who have diabetes or those whose immune system is compromised. The patient develops persistent inflammation of the external auditory canal, persistent pain, and granulation tissue in the ear canal, often with exposed bone and cranial nerve involvement. This infection does not respond to topical therapy. Aggressive treatment with topical and systemic antibiotics over several months is mandatory. Surgical debridement may be helpful in very early cases. To prevent this condition, patients not responding to routine treatment of otitis externa must be referred early to the otolaryngologist.

Foreign bodies in the external ear canal are unfortunately all too common among preschool children. Fortunately, foreign bodies in the ear do not usually represent an emergency unless the object is caustic. However, all such foreign bodies, whether a soon-to-swell popcorn kernel, a bean, a toy bead, or a trinket, are somewhat difficult to remove. Children will usually allow physicians only one good try; if the attempt is unsuccessful, general anesthesia will almost certainly be required. In the meantime, the use of ear drops containing corticosteroids is prudent.

Otitis Media

Most of the infectious or inflammatory disease processes involving the middle ear space result from dysfunction of the eustachian tube. When the eustachian tube does not open frequently enough to allow equalization between the pressure in the middle ear and that of the atmosphere, a vacuum is created, and oxygen and nitrogen are absorbed into the mucous membranes of the middle ear and the mastoid air cell systems. The consequence is either increased capillary permeability and glandular activity with resultant middle ear effusion or retraction of the tympanic membrane with possible adherence to the ossicles and the medial wall of the middle ear space. If infectious agents are present, the transudate forms an ideal culture medium, leading to otitis media.

Acute otitis media (AOM) is the most common infection for which antibacterial agents are prescribed for children in the United States. It is defined by a history of acute onset, the presence of middle ear effusion, and signs and symptoms of middle ear inflammation. By their second birthday, 75% of all children will have had at least three episodes of AOM. The organisms that most commonly cause AOM are *Streptococcus pneumoniae*, *Moraxella catarrhalis*, and *Haemophilus influenzae*. A typical history is onset of pain in one or both ears associated with behavioral changes, including crying, and often occurring in conjunction with an upper respiratory tract infection. Rarely, signs of meningeal irritation are present. Examination shows the eardrum to be red or opaque and possibly bulging, with a loss of normal landmarks secondary to an inflamed and often fluid-filled middle ear. Occasionally, infection results in a rupture of the tympanic membrane before a physician examines the child.

In 2004, the American Academy of Pediatrics (AAP) published updated guidelines for the management of AOM in an attempt to prevent unnecessary use of antibiotics, which can lead to bacterial resistance. If symptoms are not severe or diagnosis is unclear, only initial observation should be performed. The patients

should be reevaluated in 48 to 72 hours. If antibiotics are used, then high-dose amoxicillin (90 mg/kg/day) should be used first. Azithromycin, clarithromycin, or erythromycin can be used if a penicillin allergy is present. After therapy is initiated, the pain usually resolves within 3 days and normal eustachian tube function usually returns in 2 weeks. If infection persists after 3 days of antibiotic therapy, then the antibacterial agent should be changed (high-dose amoxicillin–clavulanate). If this fails, a 3-day course of parenteral ceftriaxone should be used. Patients should be followed until the middle ear space is clear, because approximately 10% of children will have persistent effusions for >10 to 12 weeks. Some patients might develop recurrent AOM, which is characterized by recurrent episodes of infection despite multiple rounds of antibiotics. Patients who experience six episodes of AOM in a 6-month period are considered candidates for tympanostomy tube placement. This allows direct access to the middle ear space, so that topical antibacterial drops may be administered.

Untreated AOM can progress to acute mastoiditis, meningitis, brain abscess, facial nerve paralysis, and labyrinthitis. Drainage was standard therapy in the preantibiotic era; however, tympanocentesis is now infrequently indicated (Table 27-6). The procedure allows the infection to drain as well as material to be obtained for culture.

TABLE 27-6 Otitis Media: Indications for Urgent Myringotomy

Drainage and Culture	Culture
Otitis media with	Immunocompromised patient
Significant sepsis	Neonate
Severe unresponsive otalgia	
Severe unresponsive headache	
Severe unresponsive fever or picket fence fever	
Facial paralysis	
Labyrinthitis	
Meningitis	
Acute mastoiditis	

Otitis media with effusion (OME) is the second most common middle ear disease, with an estimated 2.2 million diagnoses annually in the United States. OME refers to fluid in the middle ear without signs or symptoms of an infection. Tympanometry is useful in its diagnosis. OME may occur spontaneously because of poor eustachian tube function or as an inflammatory response following AOM. The eustachian tubes of children are smaller and more horizontal in orientation than those of adults, thus restricting their ability to open and prevent nasopharyngeal reflux. The function of the eustachian tube may be impaired by edema of nasopharyngeal or eustachian tube mucosa caused by infection, allergy, adenotonsillar hypertrophy, nasopharyngeal neoplasm, or cleft palate. Risk factors for OME are listed in Table 27-7.

TABLE 27-7 Risk Factors for Otitis Media with Effusion

1. Day care
2. Male gender
3. Recent upper respiratory tract infection
4. Bottle feeding
5. Cigarette smoke in the house
6. Increased number of siblings in the home

The American Academy of Otolaryngology-Head and Neck Surgery Foundation, the AAP, and the American Academy of Family Physicians published updated guidelines for the management of OME in 2016. It is a self-limiting disease, and watchful waiting is recommended for 3 months unless the child is at risk for speech deficit. Antibiotics, antihistamines, decongestants, and steroids have been shown to have no benefit. Seventy-five to ninety percent of cases resolve on their own by 3 months. A persistent effusion may create a significant hearing loss that can result in language delay and learning disability. If fluid persists for >3 months despite treatment, myringotomy with placement of middle ear ventilation tubes should be considered. Ventilation tubes allow the middle ear to aerate, reducing the accumulation of fluid and restoring normal conductive hearing.

Some patients with chronic dysfunction of the eustachian tube will experience chronic otitis media associated with a nonhealing, chronically inflamed, draining perforation of the tympanic membrane. The middle ear and mastoid mucosa are involved and may be associated with destructive complications seen in AOM. Treatment is surgical, usually consisting of a combination of tympanoplasty (repair of the ear drum) and mastoidectomy (re-establishing an aerated mastoid cavity in communication with the middle ear space).

Cholesteatoma

Cholesteatoma is a skin-lined, keratin-producing middle ear cyst that may originate from a diseased tympanic membrane. Cholesteatoma tends to develop in a setting of chronic dysfunction of the eustachian tube and chronic negative pressure in the middle ear, resulting in persistent retraction of the tympanic membrane. This retraction yields a keratin-producing “pocket” of tympanic membrane that migrates into the middle ear and mastoid bone with time and growth. Osteolytic enzymes in the basement membrane of the cholesteatoma produce osteonecrosis. The ossicular chain, facial nerve, cochlea, semicircular canals, and skull base may be infected and eroded by this process. A patient with cholesteatoma commonly has chronic and recurrent infections with hearing loss. Facial nerve paralysis, vertigo, or intracranial abscesses may be seen. Otoscopic exam may reveal a white cheesy substance along the tympanic membrane with associated granulation tissue and tympanic membrane perforation. Surgical excision is necessary.

Otosclerosis

Otosclerosis is a spontaneous abnormality of the middle ear and occasionally the inner ear in far advanced cases. It is most common in young adults causing an acquired conductive hearing loss. A small focus of spongy vascular bone involves a part or all of the stapes footplate. The result is fixation of the stapes footplate, with a

conductive hearing loss. If the cochlea becomes involved, an additional sensorineural hearing loss is produced. Otosclerosis occurs among both men and women, has a genetic predisposition, and may accelerate during pregnancy. A hearing aid may be used to amplify sound for affected patients. Most patients, however, prefer surgical replacement of the fixed stapes footplate by a prosthesis (stapedectomy).

Sensorineural Hearing Loss

Hearing loss affects 1 in 2,000 infants and may be either genetic (usually with a recessive mode of inheritance), developmental (anomalies affecting the temporal bone and the cochleovestibular apparatus), infectious in utero (cytomegalovirus, rubella, syphilis, herpes, toxoplasmosis), or associated with other perinatal factors (meningitis, severe jaundice, prematurity, hypoxia, ototoxic drugs). Early identification is imperative and rehabilitation through language interventions, hearing aids, cochlear implants, or other assistive listening devices may maximize the child's communication skills.

Acquired hearing losses may result from aging, noise exposure, ototoxic medications such as platinum base chemotherapy, and disease processes of the ear and the CNS. Presbycusis, or the hearing loss of aging, results from degeneration of the cochlea. By the age of 80, 75% of people are affected. Exposure to noise in excess of 90 dB, especially if prolonged, may injure the cochlear hair cells, causing a localized loss in the mid- to high-frequency range. Patients should be counseled on the use of noise protection. Damage to cochlear and vestibular hair cells by toxic levels of aminoglycosides has been well described. Other medications that can cause cochlear dysfunction are cisplatin, vancomycin, loop diuretics, opiates, and antimalarial agents. Erythromycin and aspirin can cause a reversible sensorineural hearing loss. Patients will frequently complain of tinnitus and trouble hearing in the presence of background noise. Hearing aids or assistive listening devices and optimizing the listening environment are usually helpful.

Vestibular Pathology

When the vestibular system is disrupted, problems ranging from imbalance to disabling vertigo are produced. As with sensorineural hearing loss, the causes vary. Vestibular neuritis involves inflammation of the vestibular nerve or the vestibular neuroepithelium believed to result from a viral cause. The condition is characterized by the acute onset of severe vertigo, which may last for a few days and gradually resolve over several weeks. It may be preceded by a viral upper respiratory tract condition or viral prodrome. Treatment is supportive and symptomatic, consisting of bed rest, short term (1 to 2 days) use of vestibular suppressants (e.g., antihistamines, benzodiazepines, and/or antiemetics), and vestibular rehabilitation.

Benign positional vertigo is an acute and rather severe vertigo lasting only a few minutes. The vertigo is reproduced by specific positioning of the head, such as looking up at a shelf, and is best diagnosed with the Dix-Hallpike maneuver. The condition is caused by canalithiasis or loose otoconia (e.g., calcium debris) in the endolymph of one of the semicircular canals. Untreated episodes may resolve spontaneously over days to weeks while canalith repositioning maneuvers (i.e., Epley maneuver) can be very effective with vestibular destructive procedures reserved for severe refractory cases.

Ménière's disease, or endolymphatic hydrops, causes episodic hearing loss, incapacitating vertigo lasting for several hours, tinnitus, and a sensation of aural fullness. This disease is usually unilateral and is associated with bulging or rupture of Reissner's membrane (see Figure 27-2) and mixing of endolymphatic fluid with perilymphatic fluid; this mixture is toxic to vestibular and cochlear hair cells. Medical treatment consists of a

low-salt diet and diuretics. Surgical decompression of the endolymphatic sac or destruction of the nerves of the inner ear or vestibule is reserved for incapacitating vertiginous symptoms that do not respond to medical treatment.

Diseases of the Facial Nerve

Because of its long circuitous course (see Figure 27-5), the facial nerve may be affected at various intracranial or extracranial sites. In general, the prognosis for the recovery of facial nerve function is good if the paralysis is incomplete or caused by reversible infection or inflammation. The prognosis is frequently poor if the paralysis is long-standing, complete, or caused by cancer or trauma to the temporal bone. See Table 27-8 for a listing of diagnoses.

TABLE 27-8 Differential Diagnosis of Facial Paralysis	
Inflammatory	Other
Infection	Tumors
Bell's palsy	Parotid cancer
Acute otitis media	Skull-base cancer
Chronic otitis media	Trauma
Herpes zoster oticus	Temporal bone fracture
Lyme disease	Facial or parotid laceration
Human immune deficiency infection	Cerebral ischemia
Inflammation	
Wegener's granulomatosis	
Sarcoidosis	

The most common process producing paralysis is idiopathic or Bell's palsy. Viral infection of the nerve with herpes simplex is supported by polymerase chain reaction analysis. Facial paresis develops in a matter of hours and may progress to complete paralysis, often with associated mastoid pain, within a period of <72 hours. Most cases resolve spontaneously. Persistent or recurrent facial paralysis warrants imaging studies to rule out the presence of a tumor.

Other infectious or inflammatory diseases known to be associated with facial paralysis include AOM, chronic otitis media, herpes zoster oticus, Lyme disease, HIV infection, sarcoidosis, and Wegener's granulomatosis. Treatment is generally medical and should be directed at the underlying cause. Facial paralysis caused by otitis media should be treated with wide myringotomy and with topical and systemic antibiotics.

Supranuclear lesions of the facial nerve, such as are seen in cerebrovascular ischemia, will frequently spare dysfunction of the forehead because these branches are connected to both crossed and uncrossed corticobulbar fibers.

Penetrating and blunt injuries involving the side of the face, the ear, or the temporal bone may affect the

facial nerve. When the main trunk or one of the branches of the nerve is involved, paralysis of the muscles supplied by that portion of the nerve may be seen. Transection of the nerve proximal to the lateral canthus should be treated by primary reanastomosis or nerve grafting.

Facial paralysis significantly affects appearance; however, the most serious side effect is an ipsilateral exposure keratitis caused by an inability to close the upper eyelid. If ignored, this keratitis may lead to corneal scarring and even blindness. To protect the eye, the application of artificial tears, ointment, and tape (to keep the eye closed while sleeping) is recommended. A tarsorrhaphy or the upper eyelid gold weight to allow better coverage of the cornea may be required.

Otologic Neoplasms

Because the skin of the external ear receives as much exposure to ultraviolet (UV) light as skin on any other area of the body, it is subject to the usual UV-light-induced skin neoplasms. Actinic keratosis is the most commonly seen. Benign neoplasms unique to the external auditory canal are osteomas and exostoses. Exostoses presents as smooth, hard nodules, usually occurring multiply and bilaterally. Osteomas are single and unilateral. If either of these produces a marked obstruction, surgical excision is indicated. Of the malignant lesions, squamous cell and basal cell carcinomas, as well as malignant melanomas, are the most common. Surgical excision is usually the best treatment, although radiation therapy may also be useful for organ preservation.

Neoplasms of the middle ear and the mastoid are extremely rare. Glomus tympanicum is a vascular paraganglioma of the middle ear. It is histologically similar to glomus tumors of the carotid body, the vagus, and the jugular bulb. Patients classically complain of unilateral pulsatile tinnitus (see Table 27-3) and hearing loss. A reddish mass may be visible beneath an otherwise normal, translucent eardrum. Surgical excision is the best treatment.

Neoplasms of the inner ear are an unusual but important cause of unilateral sensorineural hearing loss. The most common tumor, vestibular schwannoma, is a benign intracranial tumor of the eighth cranial nerve. The hallmark symptom is unilateral sensorineural hearing loss with poor word discrimination, usually accompanied by tinnitus. Late symptoms are severe vertigo, facial nerve paralysis, and ataxia. Magnetic resonance imaging (MRI) is diagnostic, and treatment includes surgical excision or stereotactic radiosurgery.

NOSE AND PARANASAL SINUSES

Anatomy

The external dorsal structures of the nose are formed by a bony and cartilaginous framework covered externally by skin and facial muscles. The upper one-third, or bony vault, of the nose consists of the paired nasal bones supported by the frontal process of the maxilla and the nasal process of the frontal bone. The cartilaginous framework consists of the upper lateral cartilages that are fused to the septal cartilage medially and the lower lateral (alar) cartilages (Figure 27-10).

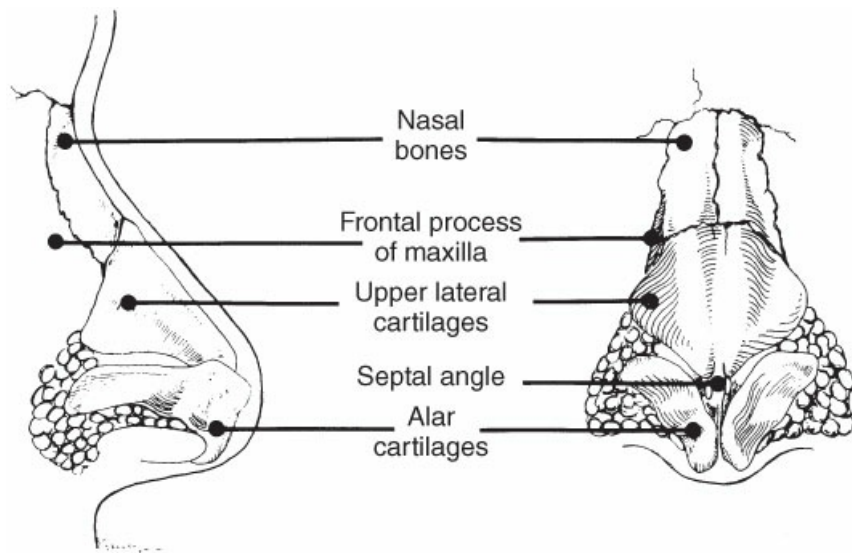

Figure 27-10 Anatomy of the nasal vault. (From Lawrence PF. *Essentials of Surgical Specialties*. 3rd ed. Philadelphia, PA: Lippincott Williams & Wilkins; 2007.)

The nasal cavity extends from the anterior nares to the posterior choanae and is divided by the nasal septum. The nasal valve, located in the anterior nasal cavity, is composed of the inferior turbinate erectile tissue, the septum, and the upper lateral cartilages. This is often the narrowest area of the adult upper airway. Common causes of nasal obstruction occur here, such as a deviated septum or enlarged turbinates. The roof of the nose is formed by the cribriform plate of the ethmoid bone. The lateral wall of the nasal cavity is configured by three overhanging scroll-like bones. These turbinates subdivide the lateral nasal wall into a corresponding meatus or opening. Drainage from the nasolacrimal duct passes into the nose through the inferior meatus. The anterior ethmoid, maxillary, and frontal sinuses open into the middle meatus (Figure 27-11). The region containing the anterior ethmoid sinus and the middle meatus is known as the **osteomeatal complex**. Obstruction here is a common cause for sinus congestion because the maxillary, anterior ethmoid, and frontal sinuses can all be affected. The posterior ethmoid cells and sphenoid drain into the superior meatus.

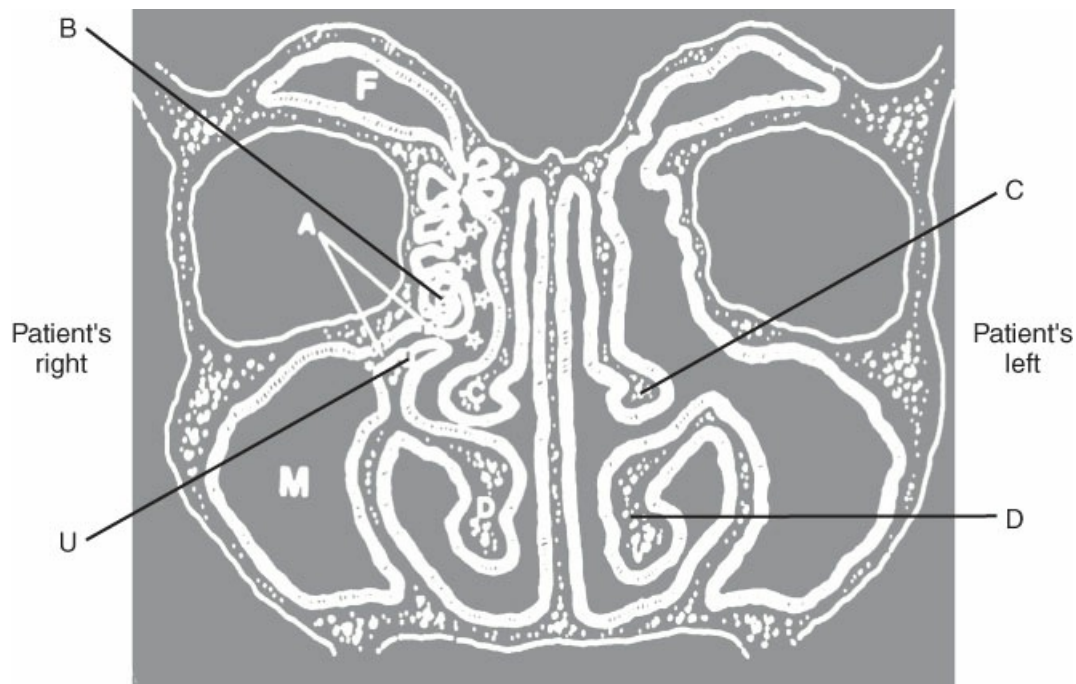

Figure 27-11 The anterior ethmoid sinus–middle meatus region (osteomeatal complex) in the coronal projection. On the patient's right, the middle meatus (*four stars*) receives drainage from the ethmoid bulla (B) and other anterior cells. Secretions from the frontal sinus (F) must pass through the ethmoidal regions, and maxillary sinus (M) secretions must pass through the ostium and the infundibulum (A) before reaching the middle meatus. The situation after functional endoscopic ethmoidectomy is shown on the patient's left. The uncinate process (U) has been removed, the anterior ethmoid cells opened, and the natural ostium of the maxillary sinus widened. The middle turbinate (C) is left intact. Also shown is the inferior turbinate (D).

Blood supply to the nose arises from both the external and the internal carotid artery systems (Figure 27-12). The sphenopalatine artery, a branch of the internal maxillary artery from the external carotid, is the primary vessel to the internal nose. It supplies the posteroinferior septum and turbinates. The anterior and posterior ethmoid arteries, branches of the ophthalmic artery from the internal carotid, supply the ethmoid and frontal sinuses, the nasal roof, and the anterosuperior septum and turbinates. Kiesselbach's plexus, a highly vascular area on the anterior septum, receives its blood supply from both the internal and the external carotid artery systems and is the source for a vast majority of nosebleeds. Not unlike the skin, the turbinates contain erectile tissue composed of numerous arteriovenous shunts, referred to as "capacitance vessels." Regulation of blood volume in these capacitance vessels, in turn, regulates nasal lumen and airflow resistance.

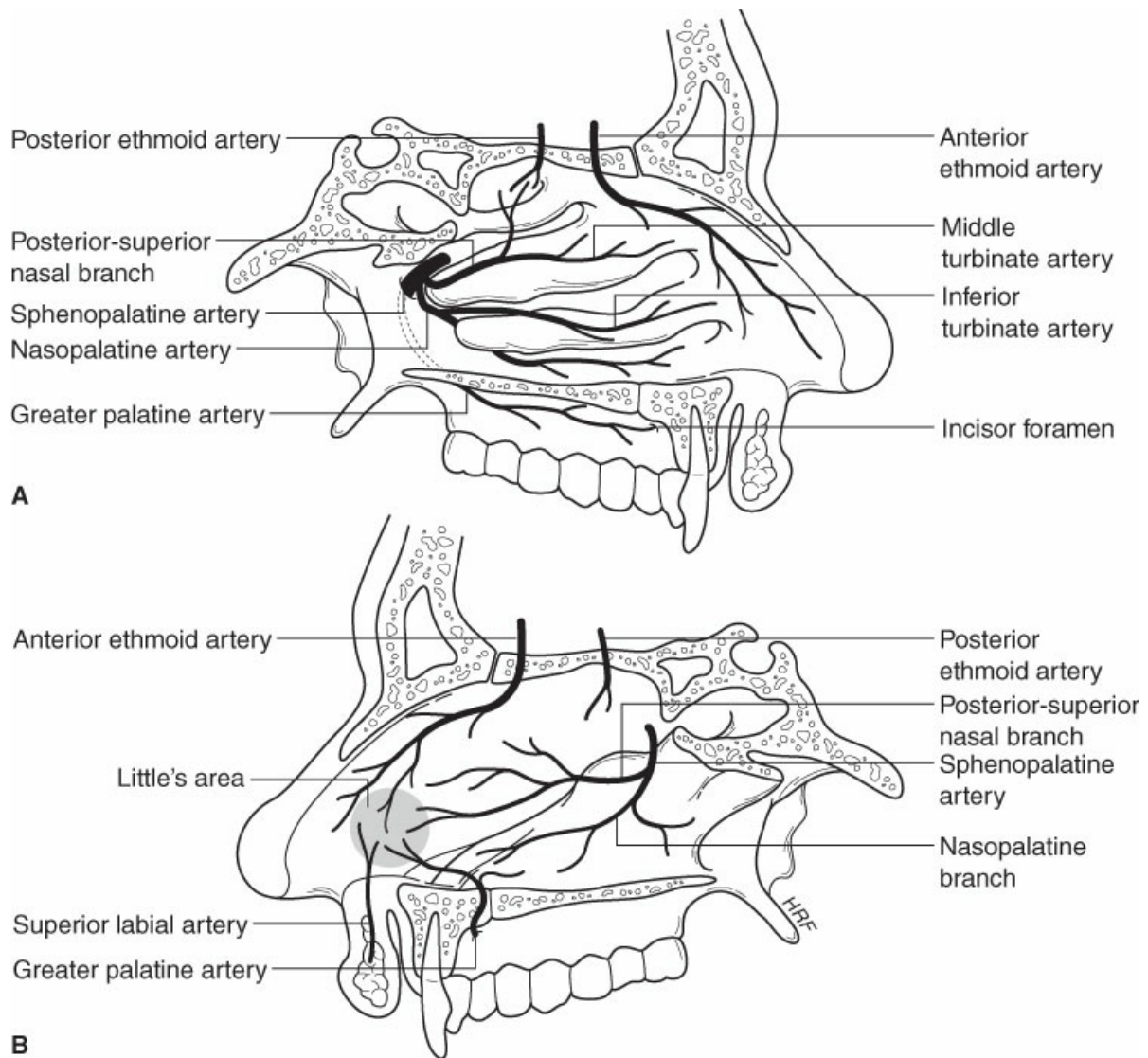

Figure 27-12 Blood supply to the nose. **A**, The arterial supply of the lateral wall of the internal nose. **B**, The arterial supply to the medial wall (septum) of the nose. (From Lawrence PF. *Essentials of Surgical Specialties*. 3rd ed. Philadelphia, PA: Lippincott Williams & Wilkins; 2007.)

Venous drainage from the nose passes through the sphenopalatine, facial, and ethmoid veins. The nose and the sinuses communicate with the orbit and the cavernous sinus through the pterygoid venous plexus of valveless emissary veins and with the anterior cranial fossa via the valveless diploic veins of the posterior frontal sinus wall. The absence of valves in this area is important to remember because simple infections of the face, nose, and sinuses can result in direct hematologic spread to the orbit and CNS. The nose is innervated by the first, fifth, and seventh cranial nerves and by fibers from the sympathetic and parasympathetic systems.

Physiology

Besides serving as the organ of olfaction, the nose is an integral part of the respiratory system. The nose filters, warms, and humidifies the air before it reaches the lungs. The optimal condition of inspired air is a temperature of 94°F, a humidity level of 80%, and a relative freedom from particulate matter. Achieving this condition requires the expenditure of an enormous amount of energy in the physical interaction of the air and

the mucosal surfaces of the nose. This interaction disrupts laminar flow and ensures increased mixing and contact with respiratory mucosa, facilitating cleansing, humidification, and heating. Any inspired particulate matter is trapped on the mucous blanket overlying the nasal epithelium. The coordinated movement of the ciliated epithelial cells of the nasal mucosa transports secretions from the nose and the paranasal sinuses to the nasopharynx, where they are swallowed. Chronic contact between mucous membranes, as would occur with intranasal and sinus deformity and edema, disrupts mucociliary clearance, resulting in stasis of secretions with localized inflammation, facial pain and headache, and bacterial colonization.

Physical Examination

Physical examination of the nose begins with both inspection and palpation of the external dorsum. Any asymmetry or collapse (i.e., from trauma) can cause narrowing of the nasal valve with resultant nasal obstruction. Complete inspection of the nasal cavities is difficult without the use of a topical decongestant, a nasal speculum, and a good light. The mucosa of the nasal cavity (septum and inferior and middle turbinates) should be inspected for signs of inflammation, telangiectasias, drainage, and lesions, including masses or polyps. Obstruction to airflow along the floor of the nose and to sinus mucociliary clearance more superiorly should be noted. Physical examination of the sinuses is also limited to inspection of the sinus ostia and to inspection and palpation of the overlying facial skin. The application of both flexible and rigid endoscopic instruments allows inspection of these concealed spaces and results in a more precise diagnosis of sinus disease.

Evaluation

Rhinorrhea

Liquid-like drainage from the nose can be unilateral, hemorrhagic, mucoid, or purulent. Patients may have obvious anterior discharge; however, postnasal drip is quite common, producing a variety of symptoms, including dysphagia, asthma exacerbations, sore throat, and hoarseness. Thin, clear-to-white secretions often imply allergic, vasomotor, or viral-induced rhinitis. Unilateral clear drainage may come from a CSF leak, warranting collection and analysis of the discharge. Purulent and foul-smelling discharge indicates bacterial infection. Nasal examination may demonstrate the discharge, especially in the region of the middle meatus; however, the absence of discharge does not rule out sinusitis. Radiographic imaging, especially coronal noncontrast CT scans of the sinuses, visualizes areas hidden from endoscopic examination and displays anatomic variation that may predispose the patient to disease. This CT scan optimally evaluates the osteomeatal complex and can be a crucial reference during sinus surgery to safely treat the sinonasal disease.

Epistaxis

Bleeding from the nose most commonly occurs anteriorly from Kiesselbach's plexus on the nasal septum. Anterior bleeding can be controlled by a nasal decongestant spray to the affected side followed by firmly compressing the alar cartilages on both sides of the septum. Posterior epistaxis may be more often associated with arteriosclerotic cardiovascular disease, hypertension, and other systemic disorders; it requires more significant intervention, as explained in the paragraph on management in the following lines.

The most common cause of epistaxis is trauma. Bleeding may develop after digital or penetrating injury to

the nasal mucosa or as a result of blunt trauma to the nose that produces secondary mucosal laceration. Septal deviations and perforations cause excessive air turbulence, drying, and focal inflammation of nasal mucosa, increasing the potential for epistaxis. Acute or allergic rhinitis, especially among children, is another common cause of nasal bleeding. Intranasal foreign bodies, usually seen in pediatric or psychiatric patients, should be suspected if there is unilateral purulent discharge or bleeding. Hereditary hemorrhagic telangiectasia, an autosomal dominant disorder exhibiting arteriovenous malformations of aerodigestive tract mucosa, is characterized by a fragility of the vascularity of the nasal mucosa, with recurrent nasal hemorrhage. Epistaxis can be an early symptom of paranasal sinus neoplasm. **Juvenile nasopharyngeal angiofibroma** is a highly vascular, benign tumor of adolescent males, with the classic symptoms of unilateral epistaxis and nasal obstruction. This tumor should always be considered in pubescent males with recurrent unilateral epistaxis.

Epistaxis may also be a sign of systemic disease. Defects in coagulation caused by anticoagulation therapy, blood dyscrasias, lymphoproliferative disorders, and immunodeficiency may cause nasal bleeding. Chronic systemic diseases predisposing patients to epistaxis include nutritional deficiencies, alcoholism, and hereditary hemorrhagic telangiectasia. Recurring or atypical epistaxis warrants a coagulopathy workup.

The initial management of epistaxis focuses on the control of acute blood loss and airway relief if necessary. If the site of bleeding can be identified, it is cauterized electrically or chemically with silver nitrate. If the site cannot be identified, an anterior nasal pack (expanding sponge) is placed. If a well-placed anterior pack fails to control bleeding (often demonstrated by continued bleeding into the pharynx), a posterior pack may be required. Posterior bleeding is often more profuse than anterior. A posterior pack seals the choanae and provides a bolster against which anterior packing can be placed to tamponade posterior nasal vessels. Foley catheters or gauze packing is seated in the nasopharynx, against the choanae with anterior traction, while a formal anterior pack is placed. Several manufactured posterior nasal pack balloons, which are easier to place and very effective, are available. Patients requiring posterior nasal packing need to be hospitalized, so that they may be monitored for further bleeding, hypoxia, or bradycardia caused by the nasocardiac reflex, aspiration of blood, and for sedation if necessary. Further, these patients may require humidified oxygen, prophylactic antibiotics, narcotic analgesia, and bed rest.

If anterior and posterior packs fail to control bleeding, the arterial supply to the bleeding portion of the nose must be addressed. The profound collateral blood supply of the nasal cavity demands ligation or embolization close to the bleeding site. Ligation of the anterior and posterior ethmoid arteries may be performed for anterosuperior epistaxis, whereas ligation or embolization of the internal maxillary artery is performed for posterior bleeding.

Nasal Congestion and Obstruction

Nasal pathologies associated with congestion, obstruction, stuffiness, or the inability to clear, blow, or breathe through the nose are usually associated with obstruction along the floor of the nasal cavity. Shelf-like spurs along the base of the septum, deviation of the entire septum, and enlarged inferior turbinates or nasal masses are usually responsible. Turbinate swelling may be due to inflammatory pathology such as viral, bacterial, allergic, or vasomotor rhinitis. All intranasal masses deserve close attention to rule out neoplasm. Other entities in the differential diagnosis include nasal polyps, pyogenic granuloma, and hypertrophic or polypoid turbinates. Polyps are rarely unilateral; thus, unilateral polyps, especially in the presence of bleeding, increase

the suspicion that the polyps may represent neoplasm. Polypoid sinusitis is rare among children and should prompt a workup to rule out cystic fibrosis and immunodeficiency.

Clinical Presentation, Diagnosis, and Treatment

Acute Viral Rhinitis

Acute viral rhinitis, or the common cold, is the most common infectious disease of human beings and is most prevalent among children younger than 5 years of age. The viral infection produces desquamation of ciliated epithelial cells. Symptoms, which vary significantly in severity, include nasal stuffiness, rhinorrhea, sneezing, and airway obstruction. There may be associated cough, headache, temperature elevation, sore throat, and generalized malaise. Mucopurulent drainage replaces the initial mucoid secretions, and resident flora may cause secondary bacterial infection. The disorder is self-limited; regeneration of epithelium occurs by approximately day 14, but return of ciliary function and relief of rhinitis symptoms may lag for several weeks.

Bacterial Rhinitis

Acute bacterial rhinitis is most commonly seen among children, but adults may also develop the condition after nasal trauma, viral upper respiratory tract infection, or surgery. The clinical presentation of acute bacterial rhinitis may be identical to that of the common cold. Causative organisms include *S. pneumoniae*, *H. influenzae*, and *Staphylococcus aureus*. Clinical signs that distinguish bacterial rhinitis from acute sinusitis may be subtle, and both conditions may occur in a patient whose defenses have been compromised by a concurrent viral inflammatory process. Treatment with oral antibiotics may shorten the course of the disease.

Chronic bacterial inflammation of the nasal cavity is relatively uncommon, and the initial clinical manifestations of congestion, obstruction, and drainage are nonspecific. If these symptoms persist despite standard medical treatment, culture and biopsy should be considered to rule out infectious causes, such as tuberculosis, syphilis, rhinoscleroma (*Klebsiella rhinoscleromatis*), and leprosy. The clinician should also consider autoimmune diseases (e.g., Wegener's granulomatosis, lupus) and lymphoproliferative disorders. Children with an indolent history of unilateral purulent nasal discharge with or without blood may be harboring a nasal foreign body.

Allergic Rhinitis

Allergic rhinitis is the most common allergic disease, affecting 20% of the population. It is a disease of the immune system, mediated by immunoglobulin E (IgE). Allergic rhinitis is caused by hypersensitivity to inhaled particulates (e.g., grass, ragweed, and tree pollens; animal dander; dust; mold spores). The disease most commonly affects children and young adults and is often associated with reactive lower respiratory tract disease. A positive family history is found in 50% of patients. Symptoms, which may be seasonal or perennial, include rhinorrhea, nasal obstruction, sneezing, and pruritus. Although pale-bluish, edematous mucosa is suggestive of the disease, no rhinoscopic findings are unique to allergic rhinitis. The results of skin tests, accomplished by injecting small amounts of extracts prepared from the culprit allergens, are usually positive, and elevated allergen-specific serum IgE levels are usually found.

Medical management begins with the identification and avoidance of offending allergens. If this measure fails to control symptoms adequately, pharmacotherapy with antihistamines, decongestants, and topical

corticosteroid nasal sprays should be tried. Topical cromolyn sodium provides symptomatic relief by preventing the degranulation of mast cells.

Allergen immunotherapy should be considered to desensitize allergic patients whose symptoms are not controlled adequately with medication and avoidance measures. Immunotherapy is usually accomplished by injecting the patient with progressively larger amounts of allergenic extract, which stimulates T-suppressor cell regulation of IgE synthesis. This treatment is effective only for disease caused by IgE mechanisms and must usually be continued for several years.

Hormonal Rhinitis

Hormonal rhinitis (rhinitis of pregnancy) most commonly occurs in association with rising endogenous estrogen levels during pregnancy. Estrogens, which cause vascular engorgement of the nose, cause the nasal congestion and obstruction occurring in association with the immediate premenstrual period and with the use of oral contraceptives. Hormonal rhinitis may also be seen in hypothyroidism resulting from extracellular edema (myxedema).

Rhinitis Medicamentosa

Rhinitis medicamentosa is a drug-induced nasal inflammation, most commonly caused by the abuse of decongestant nasal sprays. Chronic use of these medications causes rebound congestion after use, resulting in more frequent medication use and reliance. Management requires gradual withdrawal of topical decongestants, which can be eased with systemic decongestants and/or steroids.

Mucociliary Dysfunction and Nasal Polyposis

The obstruction, congestion, and rhinorrhea so familiar to chronic sinus sufferers may be the result of mucociliary dysfunction, nasal polyposis, or both. Mucociliary dysfunction involves dysfunctional sinonasal mucociliary transport. Kartagener's syndrome (immotile cilia syndrome) is a member of this group. Chronic smoke inhalation, viral rhinitis, chronic inflammatory disease, and trauma are some causes of acquired mucociliary dysfunction.

Nasal polyps are characteristically bilateral, multiple, translucent masses that arise from the osteomeatal complex and extend into the nasal cavity. Although the cause of polyps is not well understood, multiple factors are probably implicated, including chronic mucosal inflammation, injury, and obstruction. Nasal polyps are seen in the presence of reactive airway disease and asthma, aspirin hypersensitivity, and cystic fibrosis. Initial management of nasal polyps can include both topical steroids and a short course of oral steroids. Surgical excision of the polyps is reserved for those patients for whom steroids are contraindicated or ineffective in restoring adequate nasal airway. Recurrence is frequent; ethmoidectomy and the use of intranasal topical steroid sprays may help prolong time to recurrence of polyps.

Nasal and Septal Deformity

The nasal bones are the most frequently fractured bones in the body. Clinical findings of a nasal fracture include edema, ecchymosis, epistaxis, crepitus, or a palpable bony deformity. The most frequent deformity is depression of one nasal bone and outward displacement of the contralateral bone, and it usually occurs after a lateral blow. Direct frontal blows may result in flattening and widening of the nasal dorsum. If the injury is

severe, forces can be transmitted posteriorly to involve the ethmoid sinus, the medial orbital walls, and the cribriform plate, with resultant CSF rhinorrhea, hypertelorism (secondary to disruption of medial canthal tendons), and anosmia (e.g., naso-orbitoethmoidal fracture).

Evaluation of a patient with suspected nasal fracture must include inspection of the septum for hematoma. Septal hematoma is caused by the accumulation of blood between the cartilage and the overlying mucoperichondrium, effectively separating this cartilage from its blood supply. Prompt drainage is required to prevent formation of an abscess and resorption of cartilage, which can produce a saddle nose deformity. Nondisplaced fractures of the nasal bones do not require reduction. Minimal deviations of the bony dorsum, with no appreciable septal displacement, are managed with closed reduction. More complex injuries and those associated with septal displacement require open reduction with repositioning of the septum to achieve satisfactory functional and cosmetic results.

Septal deviations can be traumatic or congenital. Septal deviation may cause high-velocity, excessively turbulent airflow or chronic contact with the lateral nasal wall or turbinate producing nasal obstruction, snoring, sleep apnea, epistaxis, facial pain, headache, or sinusitis. These are treated most often with endonasal septoplasty.

Choanal Atresia

Persistence of the nasobuccal membrane during gestation results in incomplete opening of the posterior nasal cavity or choanae. Resultant choanal atresia may be unilateral or bilateral. Because the newborn is an obligate nasal breather, bilateral **choanal atresia** is a medical emergency. Diagnosis is suspected when a newborn's initial feedings result in progressive obstruction, cyanosis, choking, and aspiration. The airway obstruction is temporarily relieved by crying, because that is the only time the neonate inhales through the mouth. An inability to pass a small catheter through the nose and into the nasopharynx suggests this diagnosis. Immediate treatment includes stenting with an oral airway or endotracheal intubation. The infant should also be evaluated for other craniofacial and upper aerodigestive anomalies (e.g., cleft palate, subglottic stenosis, craniofacial synostosis, tracheoesophageal fistula) because these anomalies often cluster together. Surgical opening of the choanae with prolonged stenting is required for correction.

Acute Sinusitis

Acute sinusitis most frequently develops as a complication of a viral upper respiratory tract infection (i.e., the common cold). The symptoms of periorbital tenderness, facial pain, headache, fever, hyposmia, and purulent nasal discharge are indicative of sinusitis. Acute sinusitis is caused by ostial closure as a result of inflammatory edema from viral upper respiratory tract infection or allergies. The resultant stasis of secretions may lead to infection with bacteria. Common causative organisms in acute sinusitis are *S. pneumoniae*, *H. influenzae*, and *M. catarrhalis*. The diagnosis is usually established on the basis of clinical findings of mucopurulent nasal drainage, inflamed turbinates, pain over the anterior face, and fever. Medical therapy is begun empirically in the uncomplicated case. A 7- to 14-day course of amoxicillin-clavulanate, cefprozil, cefuroxime, clarithromycin, or loracarbef and a short course of topical decongestants and intranasal steroids are recommended. Other supportive measures include systemic decongestants, saline nasal sprays, expectorants, humidification, warm compresses, and analgesics.

Surgical treatment is indicated for acute sinusitis if the response to adequate medical therapy is poor or in

the presence of a high risk for extranasal complications of sinusitis, such as orbital infection, meningitis, intracranial sinus thrombosis, and facial cellulitis. The maxillary sinus is aspirated and irrigated through a trocar that is punctured into the sinus. Aspiration and drainage of the frontal sinus is performed through an incision in the medial supraorbital region. Ethmoidal drainage can usually be accomplished through an intranasal approach.

Chronic Sinusitis

Chronic sinusitis is one of the most common health care complaints in the United States. It results when mucosal contact disrupts mucociliary clearance or forces closure of the sinus ostium. The resulting accumulation of secretions may cause chronic inflammation, ciliary injury, hyperplasia of seromucinous glands, and increasingly viscous mucus. Sinus hypoventilation interferes with local defense mechanisms and may lead to anaerobic infection and the development of biofilms. The region of the anterior ethmoid sinus and middle meatus (osteomeatal complex) is the site of 90% of inflammatory sinus disease.

Although the symptoms of chronic sinus disease vary, most patients note a sensation of obstruction, facial pressure, pain, and/or hyposmia. The pain is often referred to areas supplied by the ophthalmic or maxillary division of the trigeminal nerve and is characterized as dull, deep, and nonpulsatile. Causes include ciliary dysfunction, immune deficiency, and nasal allergy. Structural variations that interfere with ventilation or mucociliary clearance in the osteomeatal complex will also produce chronic sinus disease.

The goals of medical therapy are to treat infection, to improve mucociliary clearance, and to maintain patency of sinus ostia. Antimicrobial treatment of chronic sinusitis is indicated in the presence of coexistent acute inflammation and for patients who have not received a prolonged course of a β -lactamase-resistant antibiotic. Topical intranasal steroid sprays are an important adjunct to antibiotic therapy because of their anti-inflammatory effect, which helps restore ostial patency. Saline nasal sprays, expectorants, smoking cessation, and increased fluid intake enhance mucociliary clearance by reducing the viscosity of mucus. Surgical treatment of chronic sinus disease focuses on the pivotal role of the osteomeatal complex and re-establishing normal ventilation, mucociliary clearance, and sinus outflow tracts (see Figure 27-11).

Nasal and Sinus Mycotic Infections

Fungal infections involving the nose and paranasal sinuses are usually caused by the opportunistic organisms *Phycomyces* (*Mucor*, *Rhizopus*) and *Aspergillus*. These normally innocuous organisms produce fulminant, invasive, frequently lethal disease among immunocompromised patients. One should maintain a high clinical suspicion in this subset of patients because this disease can invade rapidly to involve the orbit or CNS. Characteristic clinical signs are nasal pain facial hypesthesia, bloody nasal discharge, and black, necrotic turbinates. Diagnosis depends on the histologic identification of invasive fungus in biopsy specimens; nasal smears are inadequate for diagnosis. Treatment requires radical surgical debridement of all involved tissues, high-dose antifungal therapy, and a restoration of immune competence if possible.

Nasal and Sinus Neoplasms

Benign neoplasms of the sinonasal tract are treated with simple excision, in most cases for cure. Squamous papilloma is a wart-like benign neoplasm occurring at the mucocutaneous junction of the nasal vestibule. Osteoma is the most common tumor involving the paranasal sinuses. It arises in the frontoethmoid region and

is often an incidental finding of sinus radiographs. If the osteoma is asymptomatic, it can be monitored overtime. Progressively growing osteomas are removed surgically. Although histologically benign, inverting papillomas are locally invasive, and 10% to 15% may develop into squamous cell carcinoma. For this reason, wide local excision is preferred. Juvenile nasopharyngeal angiofibroma arises in the pterygomaxillary fossa and presents as a unilateral nasal mass among adolescent boys, causing epistaxis and nasal obstruction. Diagnosis is clinical and radiographic because hemorrhage from biopsy may be hazardous. Hemorrhage after surgical excision is reduced by preoperative embolization.

Malignant neoplasms of the nose and sinus represent fewer than 1% of cancers. Bony destruction shown by CT scan is highly suggestive of malignancy; MRI scan distinguishes secondary inflammatory sinus disease from primary malignancy. Diagnosis depends on biopsy. Epithelial neoplasms, such as squamous cell carcinoma, adenocarcinoma, and salivary malignancies, are predominant in this rare group of tumors and are optimally treated with wide local excision combined with irradiation. The structures of the orbit, maxilla, and anterior fossa will be affected to some extent by the treatment of these lesions. Local recurrence is the most common cause of treatment failure. Olfactory neuroblastoma (esthesioneuroblastoma), a rare malignant tumor of neuroectodermal origin, is often treated with a combination of surgery and radiation therapy. Rhabdomyosarcoma, a tumor of striated muscle, is the most common intranasal cancer among children. Advances in chemotherapy and radiation therapy techniques have reduced the role of surgery to a diagnostic procedure in most cases.

THE ORAL CAVITY AND PHARYNX

Anatomy

The oral cavity consists of the space posterior to the lips and anterior to the tonsils and soft palate (Figure 27-13). The vestibule is a space bounded by the lips anteriorly and by the cheeks, the gingiva, and the teeth posteriorly. The oral cavity is bounded anteriorly and laterally by the alveolar arches, superiorly by the hard and soft palates, and inferiorly by the tongue. The tongue is the predominant organ of the mouth and plays an integral role in chewing, swallowing food, and articulating speech. Its movements are controlled by paired extrinsic and intrinsic muscles, all of which are innervated by the hypoglossal nerve. Sensory innervation is supplied by both special visceral and general somatic nerves. The sensation of taste is transmitted from the anterior two-thirds of the tongue by the lingual nerve to the chorda tympani branch of the facial nerve. The lingual branch of the glossopharyngeal nerve carries special visceral afferent fibers from the posterior one-third of the tongue. General sensation is through branches of the fifth, ninth, and tenth cranial nerves.

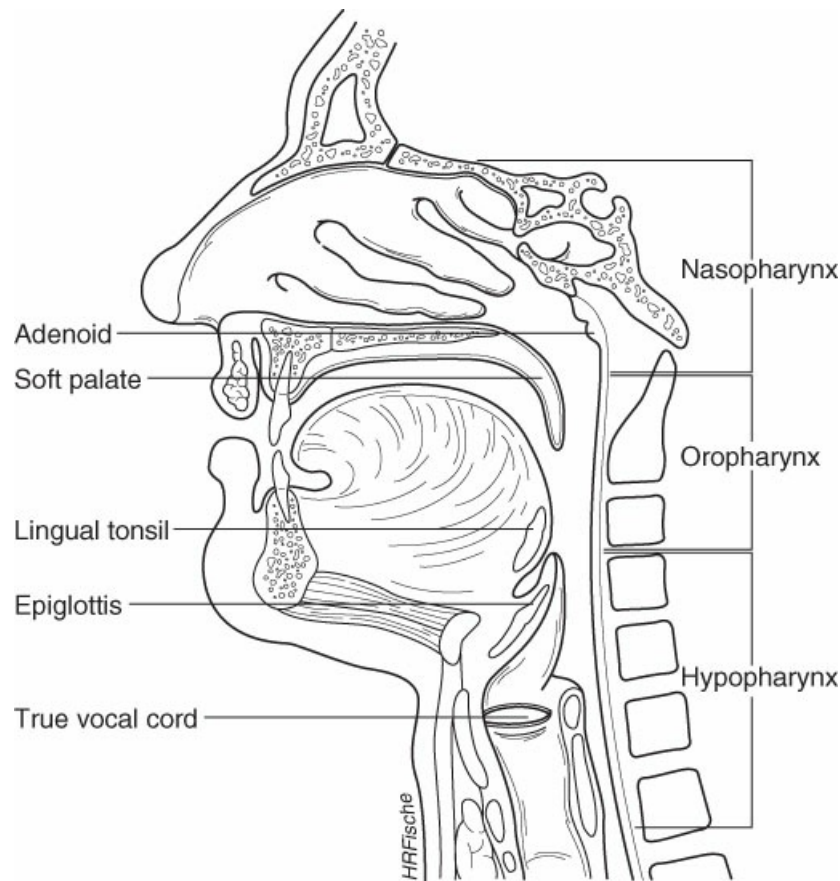

Figure 27-13 Sagittal view of the pharynx. (From Lawrence PF. *Essentials of Surgical Specialties*. 3rd ed. Philadelphia, PA: Lippincott Williams & Wilkins; 2007.)

Saliva is produced by a set of six paired major salivary glands and by hundreds of minor salivary glands. Most saliva is produced in parotid, submandibular, and sublingual major salivary glands and flows through ducts into the oral cavity. The minor salivary glands empty directly into the oral cavity and are located in the palate, the lips, the tongue, the tonsils, and the buccal mucosa. The oral cavity ends at the fauces, the archway composed of the posterior soft palate and the palatoglossal folds.

The pharynx lies posterior to the nasal cavity, the mouth, and the larynx (see Figure 27-13). The three major muscles of the pharynx are the superior, middle, and inferior constrictor muscles, which play important roles in the process of swallowing. The nasopharynx lies above the level of the soft palate and communicates with the nasal cavity through the choanae. Opening into the lateral walls of the nasopharynx are the eustachian tubes. On the posterior wall lies the adenoidal tissue.

The oropharynx extends from the level of the hyoid bone to the soft palate. It opens anteriorly into the oral cavity and contains the palatine tonsils laterally. The hypopharynx reaches from the hyoid bone to the lower border of the cricoid cartilage, where it narrows to become continuous with the esophagus. It communicates anteriorly with the larynx. Immediately lateral to the larynx are mucosal recesses called the “pyriform sinuses” that drain into the esophageal inlet through the upper esophageal sphincter or cricopharyngeus muscle.

Physiology

The oral cavity and pharynx play important roles in breathing, masticating, swallowing, and articulating speech. Each of these functions requires motor and sensory information for optimal performance.

Swallowing is divided into four phases. The first is the preparatory phase, in which a food bolus is crushed, macerated, and mixed with saliva. This preparation ensures an optimal consistency for passage to the stomach. In the second phase, voluntary control of the tongue sweeps the bolus posteriorly against the soft palate into the oropharynx. When the bolus traverses the fauces, the third phase, which is controlled involuntarily, begins. The larynx elevates, opening the pyriform sinuses and the upper esophageal sphincter. The epiglottis moves over the larynx, acting as a keel to direct food into the pyriform sinuses. The pharyngeal constrictors function as the soft palate elevates to seal the nose from the oral cavity. These movements drive the bolus to the esophageal introitus, which opens by relaxing the cricopharyngeus muscle. In the fourth phase, the esophagus drives the bolus to the stomach with primary peristaltic waves. Discoordination, lack of sensory feedback, or other anatomic derangements will lead to dysphagia, aspiration, or both.

The tongue, palate, and lips are key structures in shaping the sounds produced by the larynx into intelligible speech. Anatomic or neurologic dysfunction of these organs produces dysarthria.

Physical Examination

Physical examination of the oral cavity and pharynx is facilitated by ample lighting and the use of tongue blades for retraction of the cheeks and tongue. Congenital, inflammatory, or neoplastic abnormalities should be sought. Complete inspection includes full examination of the buccal mucosal recesses, the palate, the floor of mouth, and the dental alveolar structures. The standard instruction, movement of the tongue and palate should be observed for symmetry. Most areas of the pharynx can be inspected with direct vision, mirrors, or fiberoptic endoscopes. Digital palpation of the oral cavity and oropharynx is mandatory because many lesions may be difficult or impossible to visualize but have palpable induration or irregularity.

Evaluation

Sore Throat

Chronicity, concurrent systemic symptoms, patient age, and physical examination will help narrow the wide differential diagnosis. Sore throat for less than a week implies infection, whereas neoplasms usually cause symptoms for much longer periods and often refer pain to the ear. The presence of fever and malaise suggests infection, and weight loss over the months before treatment is sought raises the possibility of malignancy.

Snoring and Sleep Disturbance

Patients with disordered sleep may present with chronic fatigue, daytime somnolence, or right-sided heart failure. Snoring occurs more commonly as a person ages and is not necessarily pathologic in the adult. More importantly, the physician must elicit any history of apnea (i.e., cessation of breathing) during sleep. Complete examination of the upper airway is mandatory. Any significant obstruction is exacerbated during sleep, when the resting tone of the upper airway is reduced.

Dysphagia

Patients with trouble swallowing describe many different sensations. It is crucial to determine whether the

dysphagia represents a mechanical obstruction or a neurologic coordination problem. Dysphagia for solids only, or a progressive dysphagia that began with solids and progresses to include liquids, implies mechanical blockage. Chronic odynophagia (painful swallowing) associated with this type of dysphagia may indicate a possible malignancy. Patients with this condition require laryngoscopy and esophagoscopy for evaluation and possible biopsy. Transnasal esophagoscopy is a visualization technique that allows evaluation of the esophagus and stomach in clinic without the need for general anesthesia or sedation. Barium swallow study also provides useful anatomic and functional information about the oropharyngeal to esophageal phases of swallowing. Patients may describe choking, especially with liquids, representing a loss of bolus control present in neurologic problems (central as well as peripheral). Some patients may have little difficulty swallowing, yet complain of globus. Physical examination of these patients often reveals no significant findings; other causes of pharyngeal irritation, such as gastroesophageal reflux, postnasal drip, and inhaled irritants, must be considered. Treating these conditions may help relieve the symptoms.

Clinical Presentation, Diagnosis, and Treatment

Acute and Chronic Pharyngitis or Stomatitis

Inflammatory diseases of the oral cavity and the pharynx are common and frequently viral in origin. Viral upper respiratory tract infections may produce lesions of the pharynx, the oral cavity, or both. These lesions range from diffuse inflammation to vesicular eruptions. Various viruses, including parainfluenza, adenovirus, influenza, and Epstein-Barr, have been identified in pharyngotonsillitis. Viral pharyngitis or stomatitis is self-limiting and requires only symptomatic treatment. Herpes simplex virus type 1 or even type 2 may cause a painful, recurring, blistering infection that responds to early antiviral therapy. Aphthous ulceration is common in the oral cavity. Aphthous ulcers are single or multiple, shallow, painful ulcers presenting without other disease. When these lesions are recurrent or severe, topical steroids may shorten the course of the disease. If these lesions persist beyond a few weeks, biopsy should be considered.

Inflammation of the oral cavity and pharynx can also occur with the ingestion of caustic materials. Alkaline ingestion causes liquefaction necrosis, which usually results in more severe damage to the esophagus, whereas acidic ingestion causes a coagulation necrosis. It is important to remember that the severity of external and oropharyngeal damage may not correlate with the extent of esophageal or gastric injury. A seemingly benign oral examination may mask a more severe distal injury. If severe, the resulting mucosal necrosis can result in pharyngeal or esophageal perforation and airway obstruction caused by mucosal edema. Long-term strictures can require years of dilation or significant reconstructive surgery.

The most common fungal infection of the oral cavity is thrush, caused by *Candida albicans*. This infection is common in the neonate or in the adult during or following a course of systemic antibiotics or steroids as well as immunocompromised patients. Thrush responds to topical therapy with agents such as miconazole or nystatin, although more severe or recalcitrant infections may require systemic antifungal agents (e.g., ketoconazole or fluconazole).

Streptococcal pharyngitis occurs more commonly in patients older than 2 years of age. The infection is caused by α -hemolytic streptococcus, which can be cultured from the exudate of the tonsils and the pharynx. It is characterized by fever, malaise, cervical adenopathy, exudative tonsillitis, and the notable absence of cough (e.g., Centor criteria). Penicillin, administered intramuscularly or orally, provides adequate treatment

against the organism. However, if the infection recurs frequently, removal of the tonsils may be necessary.

Bacterial infections of the tonsils can be caused by various organisms, including anaerobes. Patients whose infections do not respond to penicillin may have resistant bacteria and may require a different antibiotic. Chronic or repeated acute bacterial tonsillitis may require tonsillectomy. Occasionally, the tonsillitis spreads to the peritonsillar region, resulting in peritonsillar abscess, parapharyngeal or deep neck space infection. In most cases, these infections respond to systemic antibiotics, but peritonsillar abscess usually requires aspiration or surgical drainage. Peritonsillar abscess is characterized by an asymmetry of the tonsils and swelling of the soft palate, resulting in uvular deviation and a muffled or “hot potato” voice.

Adenoidal tissue can also be infected, producing recurrent purulent nasal discharge and obstruction of the nose. If the obstruction does not respond to antibiotic therapy or is recurrent, adenoidectomy is indicated. Young patients with recurrent tonsillitis have infection of the adenoidal tissue as well. For this reason, children usually undergo simultaneous tonsillectomy and adenoidectomy. Because the adenoid may contribute to recurrent otitis media, adenoidectomy will reduce recurring otitis in some cases. Table 27-9 summarizes current indications for tonsillectomy.

TABLE 27-9 Indications for Tonsillectomy

Infectious	Other
Tonsillitis	Upper airway obstruction
Recurrent acute tonsillitis	Symptomatic
6 episodes in 1 y	Obstructive sleep apnea
3–5 episodes/y in 2 y	Suspected malignancy
3 episodes/y for <3 y	
Chronic tonsillitis	
Peritonsillar abscess	
Recurrent peritonsillar abscess	
Peritonsillar abscess when general anesthesia is required for incision and drainage of first abscess	

Congenital Anomalies

The more common congenital disorders of the oral cavity include ankyloglossia, in which the tongue is bound to the mandible because of a shortened frenulum; cleft lip, cleft palate, or both; supernumerary teeth; micrognathia; cysts of the alveolar ridge or palate; lingual thyroid; and hemangioma. If the lesions neither obstruct the airway nor interfere with swallowing, most congenital defects can be corrected surgically when the child is older.

In addition to the esthetic consequences, cleft lip also impairs the child’s ability to form an oral seal for suckling. Surgical correction is begun during the first months of life. The rule of 10s is loosely applied to timing a cleft lip repair (when the child is >10 weeks old, weighs >10 lb, and has Hgb >10). Children with cleft palates due to the inability to constrict the velopharynx have no means of separating oral from nasal

airflow or of controlling oral contents (i.e., velopharyngeal incompetence). They are incapable of normal speech articulation, and they often experience reflux into the nasal cavity when eating. In addition, they have reduced swallowing pressures, hindering their ability to open the upper esophageal sphincter for bolus transit. Further, patients with clefts involving the soft palate routinely have chronic middle ear effusions because the palatal musculature is reoriented, causing impaired opening of the eustachian tube. Cleft palate closure is performed before 2 years of age to allow for more normal speech development. Ventilation tubes are usually inserted into the tympanic membranes to treat recurrent OME. (Cleft lip and cleft palate are further discussed in Chapter 24.)

Children with Pierre Robin sequence (characterized by mandibular hypoplasia, glossoptosis or ptotic tongue, and cleft palate) are at risk for airway obstruction caused by posterior displacement of the tongue. Infants with this problem have no mandibular support for the tongue and experience choking and aspiration during feeding. Special bottles, surgical fixation of the tongue, and tracheostomy may be necessary to treat more severe cases.

Obstructive Sleep Apnea and Snoring

Obstructive sleep apnea, characterized by recurring periods of apnea during sleep and associated with respiratory efforts, may be caused by a central loss of muscle tone, causing the upper airway to collapse during the negative pressure of inspiratory flow. Apnea is defined by a drop in the oronasal thermal sensor used in a sleep study by at least 90% of its baseline value for at least 10 seconds.

Obstructive sleep apnea is more common in obese adults, especially those with nasal airway obstruction and a large neck circumference. In children, body habitus is usually normal, and hypertrophied adenoids and tonsils are present. Neuromuscular diseases and craniofacial anomalies may also lead to the condition. Snoring at night and mouth breathing are common characteristics of patients with this condition. Long-term systemic problems include cor pulmonale (right-sided heart failure secondary to chronic upper airway obstruction and pulmonary hypertension) and growth retardation. Polysomnography (sleep study) monitors electroencephalography, respiratory efforts, heart rate, and oxygen saturation during sleep. Polysomnogram helps confirm the diagnosis and determine its severity and its central or peripheral origins. The treatment of adult sleep apnea is continuous positive airway pressure (CPAP) during sleep. For obese patients, weight loss to ideal body weight is frequently curative. For patients who cannot lose weight or tolerate CPAP, modification of the upper airway with septoplasty, turbinate reduction, tonsillectomy, or soft palate reduction (uvulopalatopharyngoplasty) is frequently helpful. Other surgical procedures, such as tongue reduction, hyoid advancement, and mandibular advancement, may be helpful in selected cases. In severe cases, tracheostomy is necessary to bypass the obstructed airway.

Neoplasms

Benign neoplasms of the oral cavity and pharynx are frequently diagnosed by biopsy. Of malignant neoplasms in this region, 90% are squamous cell carcinomas. Like all head and neck carcinomas, they are strongly related to tobacco and alcohol use. These carcinomas may bleed or cause pain. New lesions are staged according to the tumor node metastasis (TNM) system proposed by the American Joint Committee on Cancer, taking into consideration tumor size and location, cervical nodal involvement, and distant metastasis. Patients whose tumors are small, with neither nodal involvement nor evidence of metastasis, have a much greater survival rate

than those with evidence of tumor spread.

Squamous cell carcinoma of the lip is associated with sun exposure and tobacco use. Lip cancers have a better prognosis than oral cavity tumors but are more aggressive than similar cutaneous squamous cell carcinomas. Carcinomas of the oral cavity usually occur on the floor of the mouth and on the mobile tongue. They may present as enlarging masses or infiltrating ulcers. Neoplasms of the tonsillar area, the retromolar trigone, or the base of the tongue may cause hemoptysis, dysphagia, dysarthria, trismus (inability to open the mouth due to pterygoid muscle involvement), odynophagia, or referred otalgia. Patients with nasopharyngeal cancer may be seen with middle ear effusion caused by mechanical obstruction of the eustachian tube. Any adult with a unilateral serous otitis should be evaluated for a nasopharyngeal tumor. These cancers, which are frequently asymptomatic, are often discovered during the workup of metastatic cervical lymph nodes.

Malignant neoplasms of the oral cavity and pharynx are treated by radiation therapy, surgery, or some combination of these treatments including adjuvant chemotherapy. Small, superficial lesions without nodal metastasis can be treated with either surgery or radiation therapy alone. Unfortunately, most cases of squamous cell carcinoma of the oral cavity and pharynx are associated with high rates of occult nodal metastasis, requiring cervical lymphadenectomy or radiation treatment. Larger primary tumors and those associated with cervical adenopathy usually require a combination of surgery and radiation therapy. Adjuvant chemotherapy can improve locoregional control and disease free survival. Many patients show equivalent overall survival rates to those treated with surgery and postoperative radiation therapy. Therefore, specific treatment schemes are tailored to the individual patient's medical and psychosocial needs.

The oral cavity and the pharynx are functionally impaired after surgery or radiation therapy. Patients with this type of impairment require a large team of physicians and therapists for rehabilitation and functional preservation. The techniques of surgical reconstruction and irradiation continue to advance with the goal of minimizing morbidity associated with treatment.

THE LARYNX

Anatomy

The larynx occupies the central compartment of the neck and has muscular attachments to the tongue, mandible, skull base, sternum, and clavicles. The laryngeal framework consists of nine cartilage structures. There are three unpaired cartilage structures (epiglottis, thyroid, and cricoid) and three paired cartilage structures (arytenoids, corniculate, and cuneiform) (Figure 27-14). The epiglottis is an anterior leaf-like structure overlying the laryngeal inlet. The shield-shaped thyroid cartilage (i.e., Adam's apple) contains the anterior origin of the vocal ligaments and is readily palpated in the adult neck. The cricoid cartilage, the only complete cartilaginous ring in the larynx, is shaped like a signet ring. It lies below the thyroid cartilage and is attached posteriorly to the cricothyroid joint, laterally to the cricothyroideus muscle, and anteriorly to the cricothyroid membrane. The paired arytenoid cartilages have a three-sided pyramidal shape and articulate with the cricoid inferiorly. They lie immediately below two small cartilages, the cuneiform and corniculate cartilages (Figure 27-15). Laterally, several intrinsic laryngeal muscles insert at the muscular process of the arytenoid. The vocal process arises medially and attaches to the vocal ligament and the vocalis muscle. Medial movement of the vocal processes adducts the vocal cords, closing the airway at the glottic opening.

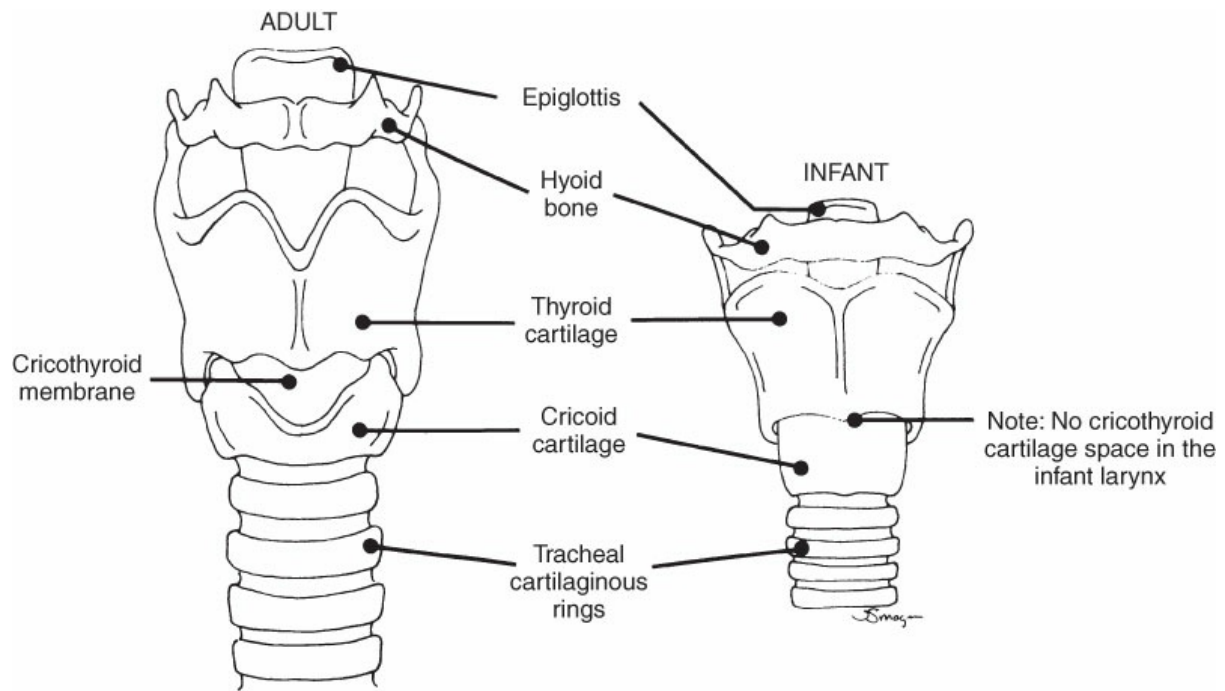

Figure 27-14 Laryngeal framework of the adult and infant. (From Lawrence PF. *Essentials of Surgical Specialties*. 3rd ed. Philadelphia, PA: Lippincott Williams & Wilkins; 2007.)

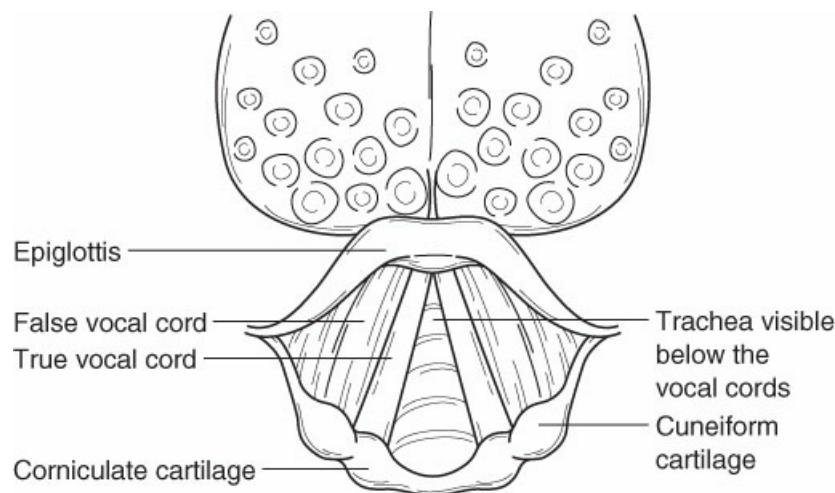

Figure 27-15 Superior view of the larynx. (From Lawrence PF. *Essentials of Surgical Specialties*. 3rd ed. Philadelphia, PA: Lippincott Williams & Wilkins; 2007.)

The muscles of the larynx are classified as extrinsic or intrinsic. The extrinsic muscles elevate and depress the larynx as a unit, whereas the intrinsic muscles move the vocal cords. The posterior cricoarytenoid muscle rotates the arytenoid laterally, abducting (opening) the vocal cords for respiration. The remainder of the intrinsic muscles adduct (close) the vocal cords for phonation, coughing, and swallowing. The vocal cords have a unique and complex structure that facilitates their vibration during phonation. The vocalis muscle is lined by three connective tissue layers and a layer of squamous epithelium.

The nerve supply to the larynx derives from two branches of the vagus nerve: the superior laryngeal nerve, which provides sensory function and innervates the cricothyroid muscle, and the recurrent laryngeal nerve,

which supplies motor functions to all remaining intrinsic muscles. The superior laryngeal nerve enters the larynx through the lateral thyrohyoid membrane. The recurrent laryngeal nerve leaves the vagus and courses around the aortic arch on the left and the subclavian artery on the right. It then ascends near the tracheoesophageal groove, branching to innervate the larynx. The left recurrent laryngeal nerve has a longer course in the chest and thus is more susceptible to injury.

The laryngeal lymphatic drainage is site dependent. The larynx is formed embryologically at the fusion of the respiratory diverticulum and the gut tube. The supraglottic larynx has a rich bilateral lymphatic drainage to the deep jugular lymph nodes. The glottic and subglottic larynx has sparse lymphatics, which drain to the pretracheal and paratracheal lymph nodes.

Physiology

The primary functions of the larynx are respiration, airway protection, and phonation. During normal respiration, the glottis opens widely, before the descent of the diaphragm. During deglutition, the larynx acts as a valve by carrying out a complex, intricately timed series of events to close the airway, thus preventing aspiration. Before the food bolus reaches the larynx, the extrinsic muscles of the larynx elevate it. This movement opens the pyriform sinuses widely, and the epiglottis covers the larynx to divert the bolus laterally into the pyriform sinuses. The false and true cords also adduct to close off the airway.

Voice is produced by the movement of air through an adducted glottis. This air movement through the narrowed, tense glottis produces a repeating wave of the vocal folds. Fine adjustments of the vocal fold tension and intrathoracic air pressure will then define both the frequency of this motion and the volume of the sound generated. This mechanism produces the rudiments of voice; however, the complex sounds of speech require the resonance of the pharyngeal, oral, and nasal cavities. Articulation of speech occurs when the voice is modified continuously by the musculature that shapes these three cavities.

Physical Examination

Special equipment is required for physical examination of the larynx and the hypopharynx. Indirect laryngoscopy requires the use of a head light and a laryngeal mirror. The patient is asked to open the mouth and protrude the tongue. The examiner gently holds the tongue out with a gauze sponge in the left hand, permitting visualization of the oropharynx. The mirror is placed against the soft palate, and the head-mounted light source is directed on the mirror. The base of the tongue, the epiglottis, and the larynx and pyriform sinuses should be visualized. The patient is asked to repeat the sound “eee” and then to take a deep breath, which allows visualization of the vocal cords in both adduction and abduction. For patients with a sensitive gag reflex, topical spray anesthetic can be applied to the posterior pharynx. A flexible fiberoptic laryngoscope also allows visualization of the hypopharynx and the larynx; after the nasal cavity has been anesthetized, the scope is passed through the nose and over the soft palate.

Evaluation

In all complaints related to the larynx and the hypopharyngeal area, certain elements of the history are critical. Basic features, such as the duration of the complaint and exacerbating and relieving characteristics, are helpful

in narrowing the differential diagnosis. Systemic signs of infection help confirm the presence of an inflammatory process, such as laryngitis or epiglottitis. Weight loss raises the suspicion of malignancy. Further, in a patient with odynophagia or dysphagia, weight loss will better define the degree of morbidity caused by the symptom. In the adult population, neoplastic disease must be considered; thus, a knowledge of risk factors such as tobacco use, alcohol use, and toxic exposure (e.g., to carcinogenic chemicals) is key.

Hoarseness

Hoarseness is related to the disruption of the normal mechanisms of voice production. The characteristics of the vocal change help distinguish motor disturbances from dysfunction of the vocal fold vibratory characteristics. Breathiness of the voice indicates incomplete adduction of the cords, which can be caused by denervation of the larynx, functional disorders, or senile atrophy of the vocalis muscle known as “presbylaryngis.” Strained or strangled vocal characteristics imply spasticity of movement. A muffled quality (“hot potato voice”) is present in patients with mass lesions or inflammatory conditions above the true vocal cords.

The patient with a roughened vocal quality has pathology of the vocal fold. Inflammatory conditions are more likely to improve and deteriorate repeatedly over time. Neoplastic voice disturbance is usually progressive; however, patients with neoplasms may have elements of a concurrent inflammatory process. The larynx of a patient with hoarseness that does not resolve over a 1-month period should be carefully visualized.

Chronic Cough

The patient with chronic cough can be very challenging to treat because the diagnosis is frequently difficult to confirm. Pulmonary causes, including bronchospastic disease without wheezing, must be carefully eliminated. Cough that occurs immediately after eating is usually the result of aspiration. Patients may also note feeling “strangled” when swallowing; this symptom occurs more commonly with liquids. The larynx is frequently irritated by a number of factors, such as postnasal drip produced by sinusitis, allergic rhinitis, and vasomotor rhinitis producing a chronic cough. Gastroesophageal reflux may cause inflammatory changes of the vocal folds, inducing cough. Children or adults with gastroesophageal reflux may develop pneumonitis when gastric secretions are aspirated, although this condition is uncommon. Drugs such as angiotensin-converting enzyme inhibitors may cause a mild edematous process of the vocal fold, inducing cough. Unfortunately, the continuous trauma of chronic cough usually induces mild edema or erythema of the larynx, leaving the physician to answer the “Which came first?” question.

Hemoptysis

Although the classic teaching is that hemoptysis is caused by lung pathology, the condition may also indicate a bleeding lesion elsewhere in the upper aerodigestive tract. The physician must also rule out the possibility of aspiration of blood from an upper aerodigestive source such as a posterior nasal bleed.

Stridor

Stridor is a high-pitched noise audible without a stethoscope that is a result of turbulent airflow through a narrowed portion of the upper airway. It represents significant obstruction of the airway and demands diagnosis. It can be characterized as inspiratory, expiratory, or biphasic (occurring during both inspiration and

expiration). One can often determine the location of stenosis just by the nature of the stridor (Figure 27-16). In general, narrowing of the airway above the level of the vocal cords results in inspiratory stridor. Stenosis at the level of the vocal cords or in the extrathoracic trachea causes biphasic stridor, and narrowing or partial obstruction of the intrathoracic trachea results in expiratory stridor. The latter is often mistaken for asthma, and patients may be improperly diagnosed and treated for some time. Patients who are not responding to asthma medications should be evaluated for possible other causes of airway narrowing.

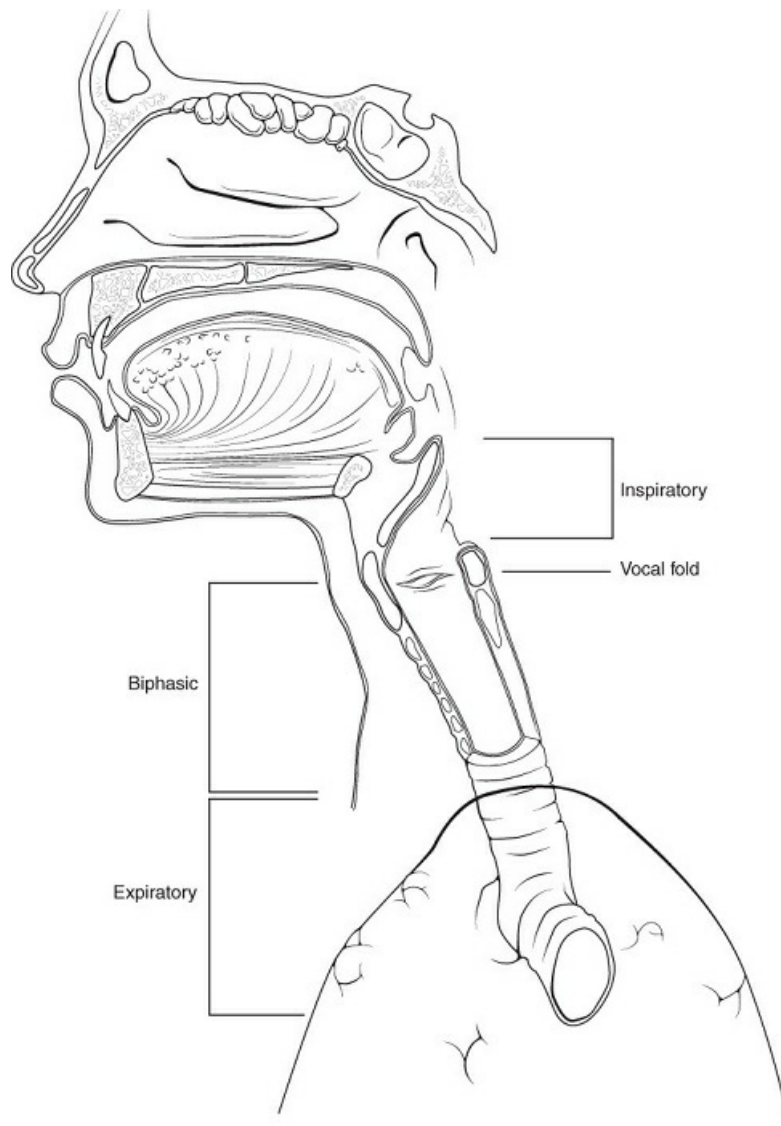

Figure 27-16 Location of airway obstruction with respect to the type of stridor. (From Lawrence PF. *Essentials of Surgical Specialties*. 3rd ed. Philadelphia, PA: Lippincott Williams & Wilkins; 2007.)

In the infant, laryngomalacia, subglottic stenosis, laryngeal webs, and benign neoplasms are the most likely diagnoses; laryngoscopy or bronchoscopy is required for evaluation. Associated systemic illness in a child implies laryngotracheobronchitis or tracheitis and epiglottitis. In the adult, these illnesses are less commonly associated with stridor and airway compromise because of the increased size of the adult glottis and its ability to tolerate the associated edema. In stridorous adults, neoplasm is more frequently diagnosed. Table 27-10 lists the common causes of stridor in adults and children.

TABLE 27-10 Common Causes of Stridor

Inspiratory	Pediatric	Adult
Inspiratory	Laryngomalacia	Neoplasm
	Epiglottitis	Angioedema
	Foreign body	Trauma to larynx
Biphasic	Croup	Vocal cord neoplasm
	Vocal cord web	Vocal cord paralysis
	Vocal cord paralysis	Laryngeal trauma
	Tracheomalacia	Subglottic stenosis
	Subglottic hemangioma	
	Vascular rings or slings	
Expiratory	Foreign body (tracheal or bronchus)	Tracheal neoplasm
	Asthma	Bronchial neoplasm
	Broncheomalacia	Foreign body

Odynophagia and Dysphagia

Patients with difficulty swallowing describe an inability to pass food, pain with swallowing, or the feeling of something caught in the throat (known as “globus sensation”). The physician must first identify the consistency of the food that causes symptoms. Neuromuscular disorders will first affect the ability to swallow liquids, but will eventually affect swallowing of foods of all consistencies. Difficulty in passing solid foods implies a mechanical obstruction, such as stricture, neoplasm, or diverticulum. An adult with chronic pain on swallowing requires careful evaluation to rule out malignancy. Unfortunately, superficial lesions can be quite painful and may escape radiologic assessment. Patients with risk factors for malignancies who have chronic unexplained odynophagia must undergo complete assessment of the upper aerodigestive tract. Globus is quite common and can be associated with inflammation, although frequently, no demonstrable pathology is found on further exam. A history of swallowing a sharp food bolus that may have scratched the pharynx may be helpful. Symptoms that persist for >1 month should be further evaluated.

Clinical Presentation, Diagnosis, and Treatment

Pediatric Structural Pathology

Laryngomalacia is the most common cause of stridor among infants, accounting for 60% of all cases. The supraglottic structures prolapse into the airway, producing inspiratory stridor. The condition is present at birth and is frequently noted in premature infants; most children will be seen during the first 2 months of life. The stridor worsens when the child is in the supine position or feeding but rarely results in severe distress. Diagnosis is permitted by flexible laryngoscopy, which demonstrates the airway collapse during spontaneous ventilation. Rigid laryngoscopy under general anesthesia will also demonstrate severe cases of malacia. The symptoms are usually self-limiting, with spontaneous recovery by the second year of life. Parents should be

reassured but should also be advised to avoid keeping the baby in the supine position, especially during sleep. In the rare severe case, resecting redundant supraglottic tissue can be beneficial. This procedure, termed “supraglottoplasty,” is generally reserved for patients with worrisome apnea spells or failure to thrive.

Tracheomalacia is seen as expiratory or biphasic stridor caused by collapse of the trachea in the anterior–posterior direction. The cartilage is often abnormally shaped and soft. Spontaneous resolution can usually be expected by the time the child reaches 18 months of age. Occasionally, surgical treatment (e.g., trachelopexy) is required.

In the infant, the subglottic airway is the narrowest region of the upper airway. Stenosis of this region can occur congenitally but more commonly results from local trauma, such as prolonged intubation. If severe, this condition causes biphasic stridor. In most cases, children with mild stenosis are seen with stridor during upper respiratory tract infections or after intubation. Even the slightest circumferential narrowing of the airway results in significant reduction of the total area. The narrowed subglottis becomes critical with additional airway edema, and the child develops stridor or recurrent **croup**. These exacerbations usually respond to conservative measures, such as nebulized racemic epinephrine and systemic corticosteroids. The problem often resolves as the infant grows because the stenotic segment enlarges along with the rest of the larynx.

Vocal cord webs are usually membranous and usually involve the anterior true cords. Congenital webs are formed when normal embryonic laryngeal recanalization fails to occur. More commonly, they result from trauma and subsequent scarring of the anterior commissure. They may cause hoarseness or stridor, depending on their extent. The recommended treatment is endoscopic laser excision, although rarely, an open surgical repair is required.

Blunt and Penetrating Trauma of the Larynx

Laryngeal injuries can be immediately life threatening because they may cause airway obstruction. The upper airway must be carefully assessed for fractures or endolaryngeal trauma; if it is compromised, it should be secured by tracheotomy. A fractured larynx can lead to false passage or laryngotracheal separation on attempted oral intubation. Diagnosis of these injuries is facilitated by laryngeal examination. Findings such as neck tenderness, palpable laryngeal stepoffs, voice change, the presence of subcutaneous emphysema, glottic mucosal disruption, or hematoma indicate possible laryngeal fracture. Blunt injuries causing fracture may escape detection if the patient is intubated for other reasons; the fracture may be discovered when attempts to extubate are unsuccessful. Penetrating injuries are readily apparent and usually require surgical repair.

Tracheal and Subglottic Stenosis

Trauma to the trachea can also occur from internal injury, the most common of which is prolonged intubation. The pressure of the endotracheal tube cuff can cause local ischemia and subsequent mucosal damage. If perichondritis and chondritis follow, significant scarring may occur. Occasionally, the cartilage is damaged, leaving a malacic segment that collapses on inspiration. A tracheostomy may also cause tracheal narrowing. These conditions may occur days to months after extubation as the scar continues to contract. Treatment with sleeve resection of the trachea is usually necessary. Occasionally, endoscopic laser excisions and dilations can be curative if the stenotic segment is <1 cm in length. Recently, the topical application of mitomycin C, a potent fibroblast inhibitor, to a freshly dilated segment has shown promise in preventing recurrent stenosis.

Inflammatory Conditions

Patients of all age groups can suffer inflammatory processes of the larynx, usually causing hoarseness. Infectious conditions may cause odynophagia and systemic symptoms. The larynx of a child is substantially smaller than that of an adult, and the swelling caused by laryngeal infections can produce life-threatening airway compromise.

Epiglottitis

Epiglottitis is a potentially lethal inflammation of the supraglottis, usually caused by the bacteria *H. influenzae*. The incidence of epiglottitis has reduced substantially with the introduction of the *H. influenzae* vaccine. The condition occurs most commonly among children 3 to 6 years of age, but may also occur well into adulthood. The child is seen with a sudden onset of fever and stridor. Physical examination reveals a child in moderate to severe distress sitting upright with the head hyperextended to straighten the upper airway in an effort to facilitate air exchange. The child may be drooling and may also have severe odynophagia. A tongue blade must not be used to examine the child's throat because this may produce severe laryngospasm and loss of the airway. The child should be kept calm; if the child's condition permits, a portable lateral neck radiograph should be made to look for loss or blunting of the usual sharp borders and thin contour of the epiglottis.

If epiglottitis is considered, the child is taken to the operating room for anesthesia, direct laryngoscopy, and oral intubation. A nasotracheal tube is often inserted later because it is more stable and less likely to become displaced. In addition to an experienced anesthesiologist, an otolaryngologist or pediatric surgeon should be in attendance in the event that intubation cannot be carried out and bronchoscopy, tracheostomy, or both become necessary. Once the airway is established, cultures are taken, and treatment with intravenous antibiotics effective against *H. influenzae* is instituted. From the operating room, the child is taken to the intensive care unit, where the nasotracheal (preferable) or orotracheal tube is kept secure. The edema usually resolves rapidly and the child can be extubated within 72 hours.

Croup

Laryngotracheobronchitis, frequently referred to as croup, most commonly affects children 2 years of age or younger. It is viral in origin and generally affects the subglottic larynx, although it may extend the length of the trachea. The child is seen with symptoms of an upper respiratory tract infection of a few days' duration. Over a period of several hours, the child develops a barking cough as the primary symptom. Fever is usually low grade or absent. Physical examination reveals an irritable infant with mild stridor and barking cough. A lateral neck film reveals a normal epiglottis but a narrowed subglottic air column (known as a "steeple sign"). Treatment is based on the severity of symptoms. In mild cases, cool humidified air alone suffices. In moderate cases, racemic epinephrine treatments may be required in the emergency room. In severe cases, the child may require hospitalization, with frequent racemic epinephrine treatments and intravenous or aerosol administration of steroids to reduce inflammation. Rarely, the airway distress is so severe that endotracheal intubation is required to secure the airway. The edema from croup resolves more slowly than that from epiglottitis, often requiring 5 to 7 days for full resolution. Because several viruses cause croup, recurrence is common. Rarely, bacterial tracheitis is seen and is associated with a more virulent course, requiring intubation and therapeutic bronchoscopy.

Laryngitis

The most common inflammatory condition of the larynx among adults is acute laryngitis. It is usually viral in origin, causing hoarseness and symptoms of upper respiratory tract infection. Examination of the vocal cords reveals edema and erythema. The disease usually resolves spontaneously, but improvement can be expedited with humidification and voice rest. Fungal laryngitis in patients on inhaled steroid therapy may require systemic treatment because this area is difficult to treat with topical antifungals. It should be emphasized that an adult with hoarseness that persists for >1 month should undergo examination of the vocal cords and possible biopsy.

Chronic laryngitis is precipitated by chronic irritation of the larynx, usually resulting in painless dysphonia. The vocal cords are erythematous, with some degree of edema. In some cases, the edema becomes quite pronounced and is described as “polypoid degeneration”; occasionally, classic polyps form and should be excised. The treatment is removal of the irritating condition, which is usually an inhaled irritant (e.g., tobacco smoke, an allergen, or some noxious compound). Gastroesophageal reflux and postnasal drainage of inflammatory mucus may also lead to chronic laryngitis.

Vocal Cord Paralysis

Simple unilateral vocal cord paralysis usually causes a weak, breathy voice and sometimes aspiration. The patient will commonly relate coughing when swallowing thin liquids. The cause is frequently denervation. The recurrent laryngeal nerve can be traumatized or iatrogenically injured during carotid, thyroid, or thoracic surgical procedures. Central lesions, such as brain stem stroke, amyotrophic lateral sclerosis, and multiple sclerosis, will usually have other neurologic manifestations. Tumor at the base of skull or within the lung, thyroid, esophagus, hypopharynx, or larynx may disrupt the innervation of a vocal cord if it extends to involve the nerve. Unilateral vocal cord paralysis can be a congenital defect, usually caused by trauma resulting from stretching the recurrent laryngeal nerve during pregnancy or delivery. Often, the workup will reveal no cause (i.e., idiopathic vocal cord paralysis). Idiopathic vocal cord paralysis is probably viral related and behaves similar to other cranial nerve neuropathies in that it may reverse itself without treatment. If after 6 to 12 months no function returns and the patient has an uncompensated paralysis, the paralyzed vocal cord can be medialized. This procedure allows the mobile contralateral vocal cord to approximate the paralyzed cord, producing voice and protecting the airway (Figure 27-17).

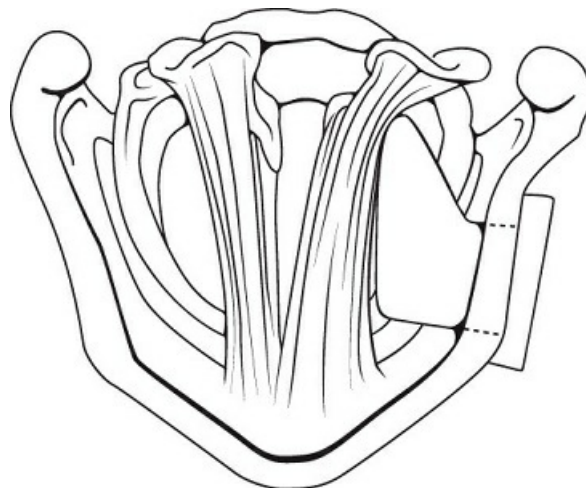

Figure 27-17 Coronal section of the larynx at the level of the vocal cords. An implant has been surgically placed on the left inside of the thyroid cartilage to medialize the left vocal cord. (From Lawrence PF. *Essentials of Surgical Specialties*. 3rd ed. Philadelphia, PA: Lippincott Williams & Wilkins; 2007.)

Bilateral vocal cord paralysis is quite uncommon and may be caused by central and systemic pathology. Adults with this condition will have a near-normal voice and a marked biphasic stridor. Both vocal cords can be paralyzed at birth because of a brain stem lesion, such as Arnold-Chiari malformation. Initial treatment for airway distress is intubation. Tracheotomy is usually performed in cases with airway distress. Tracheotomy preserves the normal voice and provides an adequate airway. Frequently, patients find the secretions and management associated with a long-term tracheostomy unsatisfactory. In those cases, vocal cord lateralization procedures, unilateral arytenoidectomy, or unilateral vocal cordotomy can be performed. These procedures will compromise the voice as they enlarge the laryngeal airway. Reinnervation procedures have been reported, but are generally unsuccessful.

Chronic Lesions of the Vocal Folds

Vocal cord nodules are a common cause of chronic hoarseness and occur in children and adults. They are usually the result of localized chronic inflammation from improper vocal use and vocal abuse. Also known as “singer’s nodules,” they may occur among vocalists, especially those without voice training. Examination reveals symmetrical white nodules at the junction of the anterior and middle third of the true vocal cords, the site of the highest amount of mucosal trauma during phonation. Correcting the patterns of voice use and abuse through diligent voice training will in many cases enable spontaneous clearing of nodules. Without speech or voice therapy, the nodules are likely to recur.

Granuloma formation can occur at the posterior true vocal cord near the vocal process of the arytenoid cartilage as a result of local trauma, usually in the presence of gastroesophageal reflux. Granuloma formation is frequently associated with endotracheal intubation or repeated vocal trauma, such as throat clearing and chronic cough. The condition will frequently respond to aggressive treatment of the gastroesophageal reflux, antibiotics, and a short course of corticosteroids. Lesions that do not respond to the above-mentioned measures can be treated by injection of botulinum toxin (Botox) into the laryngeal adductors (thyroarytenoid and lateral cricothyroid muscles). Botox provides neuromuscular paralysis by preventing the release of presynaptic acetylcholine. This results in a less forceful adduction of the vocal cords, which allows the granuloma to resolve and the area to heal. In rare instances, granulomas are removed surgically because they cause airway obstruction, or to rule out malignancy.

Benign Neoplasms of the Larynx

The most common benign tumor in children is the squamous papilloma, which can also involve the trachea and the bronchi. The papilloma is an epithelial lesion of connective tissue covered by squamous epithelium that may be keratinized. Papillomas are believed to be caused by viruses and to be influenced by hormonal changes, as evidenced by their tendency to remit spontaneously around the time of puberty. Papillomas usually involve the anterior portions of the vocal cords but can also involve the false cords superiorly and the immediate subglottic area. In children, onset usually occurs before the age of 5 potentially via vertical transmission from the mother, and the condition can persist until late adolescence. Papillomas arising in

adults are not as aggressive. Papillomas spread by manipulation and can seed up and down the respiratory tract. For this reason, tracheostomy should be avoided unless absolutely necessary for severe disease burden.

Treatment is endoscopic laser ablation of the papilloma. Radiation therapy is not helpful. Systemic therapies, such as α interferon, ribavirin, acyclovir, and indole 3, are currently under investigation for more severe cases. It is difficult to determine the best treatment because the natural history of this disease involves waxing and waning of severity.

Subglottic and tracheal **hemangiomas** are vascular lesions seen during the first year of life in association with stridor and cutaneous hemangiomas. Like hemangiomas of the skin, they usually regress by 4 years of age; thus, a conservative approach is warranted. If these lesions cannot be managed with a β blocker, surgical treatment in the form of endoscopic laser excision or tracheotomy may be necessary. Steroids have also been used with varying degrees of success.

Malignant Neoplasms of the Larynx

The most common laryngeal malignancy is squamous cell carcinoma; all other malignancies combined make up <5% of laryngeal malignancy. In most populations, the incidence of laryngeal malignancy is 10% that of lung cancer. Tobacco smoking and alcohol are strong risk factors. The peak incidence is in the sixth and seventh decades of life; men are affected more commonly than women.

A diagnosis of carcinoma of the larynx requires a biopsy of the lesion or an obvious lymph node metastasis. In addition to indirect mirror and fiberoptic examination of the dynamic larynx in the awake patient, direct operative laryngoscopy under general anesthesia best delineates the extent of mucosal involvement. CT or MRI scans can demonstrate the depth of invasion and lymph adenopathy. New lesions found in the larynx are then staged according to the system proposed by the American Joint Committee on Cancer, accounting for tumor size and location, cervical nodal involvement, and metastasis. Patients whose tumors are small, with no nodal involvement and no evidence of metastasis, have a much greater survival rate than those with an evidence of tumor spread.

Primary treatment methods are surgery and radiation therapy. Chemotherapy given in conjunction with radiation therapy improves the survival rates for advanced stages of larynx cancer and obviates the need for surgery in select cases. For end-stage malignancies, chemotherapy has been used palliatively with limited success. To determine the therapeutic modality, the size and location of the tumor, the presence or absence of cervical lymph node involvement, and the patient's own desires and physical status are taken into account.

The surgery for laryngeal carcinoma is dictated by the primary tumor and the patient's premorbid conditions. Endoscopic excision or partial laryngectomy is used with good success for small tumors. Total laryngectomy is reserved for larger lesions and for smaller lesions in patients with marginal pulmonary lung function who could not tolerate aspiration. This completely disconnects the airway from the alimentary tract. The trachea is matured as a stoma to the skin at the base of the neck above the sternal notch. Once laryngectomy has been performed, it is important to note that the patient cannot be intubated orally. Postoperatively, verbal communication is accomplished by using an electrolarynx or by using the esophagus and the neopharynx to produce a vibratory noise. A one-way prosthetic valve may be placed into a surgically created fistula between the esophagus and tracheostoma, thus allowing the patient to produce this esophageal speech.

Radiation therapy can be delivered to the larynx alone with little morbidity. Small tumors are usually treated with radiation therapy, particularly when they involve the true vocal cords without paraglottic spread. For small superficial cancers of the larynx with no cervical node involvement, either surgery or radiation therapy will produce a 3-year survival rate >90%. Tumors of the supraglottic larynx are associated with a high rate of lymph node metastasis, and even small lesions without palpable adenopathy will necessitate treatment of the neck. Patients treated with radiation for supraglottic cancers must have a much larger proportion of the neck treated than those with glottic cancers. Therefore, the morbidity rates associated with irradiation increase. Surgical treatment is used for patients whose disease recurs or does not respond to therapy.

The presence of cervical adenopathy in laryngeal carcinoma is an indicator of a much poorer prognosis, reducing the predicted 5-year survival rate by as much as 70%. These advanced-stage lesions are frequently treated with a combination of irradiation and surgery. Chemotherapy may also be used to increase the radiosensitivity of the tumor in certain cases.

THE NECK AND SALIVARY GLANDS

Anatomy

A significant portion of any gross anatomy course is spent covering the complex structures of the neck. The neck serves two basic functions. It is a portal through which a vast array of visceral and neurovascular structures traverse, and it also serves as the fifth limb, allowing movement of the head. The musculature connects the cervical vertebrae to move the head and to elevate the ribs and the shoulder girdle. The sternocleidomastoid muscle divides the neck into two triangles—anterior and posterior. The anterior triangle of the neck is bounded medially by the midline of the neck, superiorly by the angle of the mandible, posteriorly by the sternocleidomastoid muscle, and inferiorly by the clavicle. The posterior triangle is bounded medially by the sternocleidomastoid muscle, superiorly by the mastoid tip and the superior nuchal line, posteriorly by the trapezius muscle, and inferiorly by the clavicle. Normal structures in the anterior triangle that can be seen or palpated include the sternocleidomastoid muscle, the hyoid bone, the larynx, the trachea, the thyroid gland, the parotid gland, and the submandibular gland. Deep to the sternocleidomastoid muscle in the anterior triangle lies the carotid sheath, which contains the common, external, and internal carotid arteries; the internal jugular vein; the vagus nerve; the sympathetic chain; and the deep jugular lymph nodes. The lymphatics drain the mucosal surfaces of the upper aerodigestive tract (Figure 27-18). This leads to a somewhat predictable spread of infection or tumor into the cervical lymphatics.

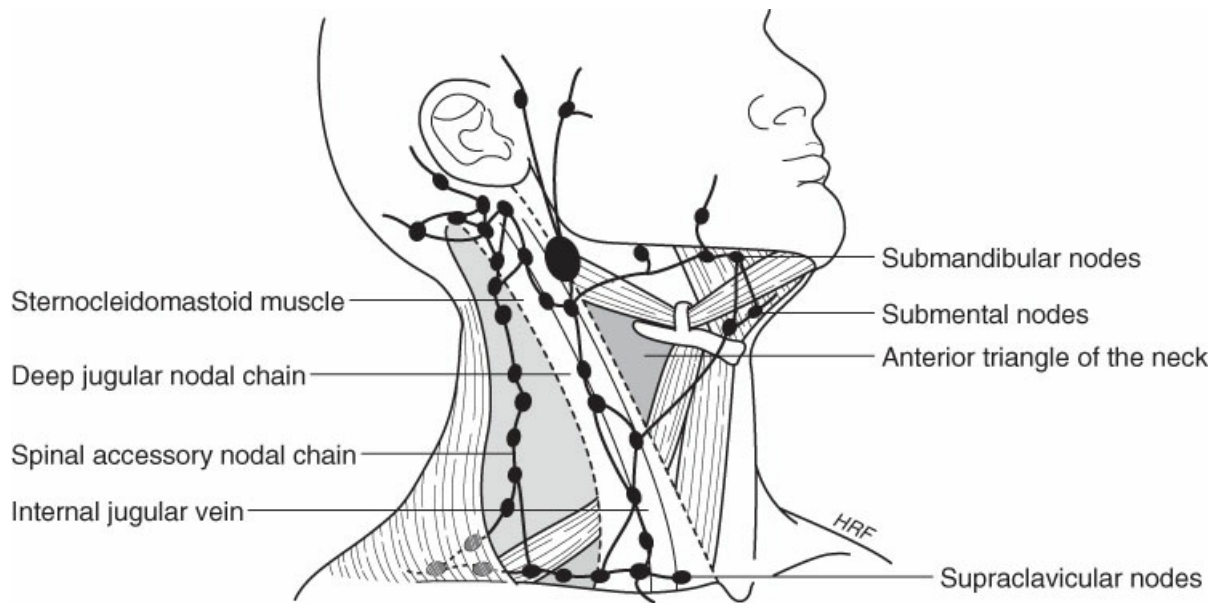

Figure 27-18 The cervical lymphatics. (From Lawrence PF. *Essentials of Surgical Specialties*. 3rd ed. Philadelphia, PA: Lippincott Williams & Wilkins; 2007.)

Four distinct layers of cervical fascia envelop the contents of the neck. Deep to the skin is the superficial cervical fascia encompassing the platysma muscle. Immediately below the platysma is the investing, or superficial, layer of the deep cervical fascia, which splits to envelop the sternocleidomastoid and strap muscles. The visceral, or middle, layer of deep fascia envelops the thyroid, pharynx, larynx, and trachea. Laterally, the middle layer forms the carotid sheath. The deepest layer is the prevertebral fascia, enveloping the paraspinal musculature of the neck.

The major salivary glands are the parotid, the submandibular, and the sublingual glands (Figure 27-19). These paired glands are located outside the mucosa of the oral cavity, to which they are connected by ducts. The minor salivary glands are scattered throughout the oral cavity and the oropharynx. They lie just deep to the mucosa and connect with the oral cavity and the pharynx by way of rudimentary ducts.



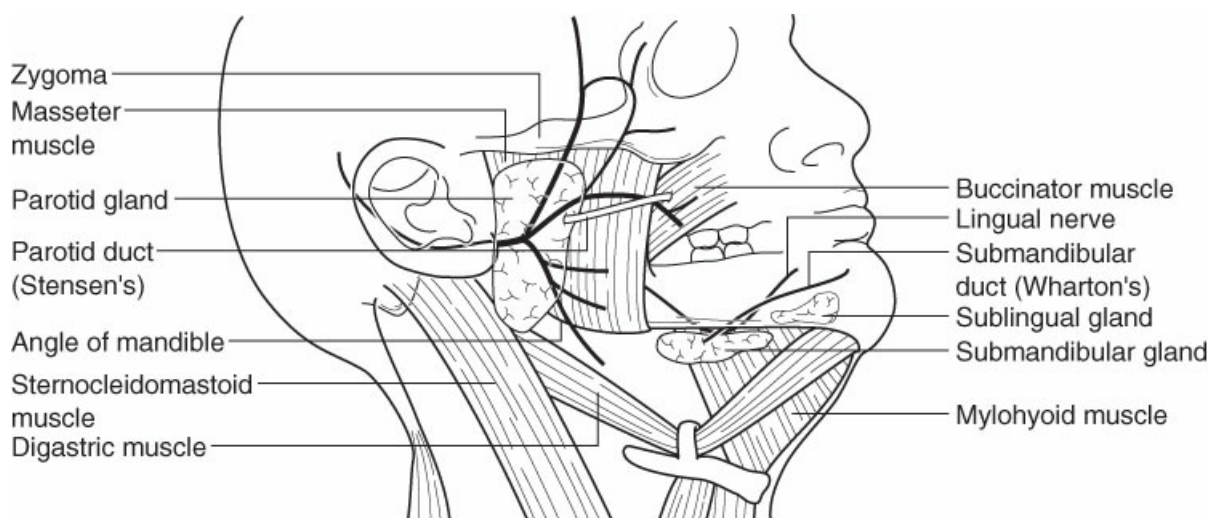

Figure 27-19 Anatomy of the parotid and submandibular glands. (From Lawrence PF. *Essentials of Surgical Specialties*. 3rd ed. Philadelphia, PA: Lippincott Williams & Wilkins; 2007.)

The parotid gland is the largest salivary gland. It lies anterior to the ear, overlying the masseter muscle, and has a tail portion that extends inferiorly to the mandibular angle and posteriorly below the mastoid tip. Its duct (Stensen's) arises anteriorly approximately 1 cm below the zygoma. It traverses the masseter muscle and terminates orally in an ampulla opposite the second maxillary molar tooth. The most important of the multiple nerves associated with the parotid gland is the facial nerve, which exits the mastoid bone through the stylomastoid foramen and passes through the center of the gland, where it branches into the cervical, marginal mandibular, buccal, zygomatic, and temporal motor nerves. The secretomotor supply to the gland is parasympathetic via the ninth cranial nerve from the inferior salivatory nucleus in the brain stem.

The submandibular gland lies in a concavity inferior to the mandible, between the anterior and posterior bellies of the digastric muscle. Its duct (Wharton's) runs anteriorly from the gland between the mylohyoid and hyoglossus muscles. It ends in an ampulla immediately adjacent to the lingual frenulum in the anterior floor of mouth. The parasympathetic secretomotor nerve supply is derived from the superior salivatory nucleus by way of the chorda tympani and the lingual nerves.

The sublingual gland, the smallest of the major glands, lies directly under the oral mucosa, forming a ridge next to the tongue in the lateral floor of mouth. The gland empties directly into the oral cavity through several ducts on its superior surface. It lies close to the superior part of the submandibular gland, and minor sublingual ducts may enter the submandibular gland. The secretomotor nerve supply is the same as that of the submandibular gland.

Physiology

The salivary glands produce approximately 500 mL of saliva per day, of which 90% is secreted by the parotid and submandibular glands. Saliva acts both as a lubricant and as a protective agent throughout the upper aerodigestive tract. It promotes clearing of debris and bacteria, sweeping these contaminants into the lower gastrointestinal tract. It also helps maintain oral and dental hygiene and indirectly aids in maintaining hydration. The main digestive enzyme of saliva is β -amylase, which is important for the enzymatic breakdown of starch.

Physical Examination

The physical examination must be performed in a systematic way to avoid omitting a structure. Visual inspection for lesions and scars on the skin and for signs of muscular atrophy or deformity must always precede palpation. Then, the parotid gland should be palpated. To allow complete assessment of the submandibular triangle, a gloved finger should first be inserted into the floor of the mouth, allowing bimanual palpation. Otherwise, the contents of the submandibular triangle will elevate on palpation. The anterior triangle should be palpated to assess the cervical lymphatics and anterior airway cartilages. Then the posterior triangle should be palpated for masses. The thyroid gland should be palpated anteriorly by insinuating the fingers between the trachea and the sternocleidomastoid muscle. Having the patient swallow will cause the gland to move under the palpating fingers, facilitating the detection of nodules.

Evaluation

Patients with a neck mass present a diagnostic challenge because the differential diagnosis is quite lengthy. In broad categories, these lesions are traumatic, congenital, inflammatory, or neoplastic. The temporal history of the lesion, associated pain, systemic manifestations of disease, and other symptoms of aerodigestive pathology are quite important. Past medical history and patient demographics complete the information required to shape the differential diagnosis. The location of the lesion is also important. The tail of the parotid and the submandibular gland are frequently confused with adenopathy. It is important to note that with age the submandibular gland may descend in the neck to become “low lying” or ptotic. Certain bony protuberances, such as the angle of the jaw and the transverse process of C-1, can be mistaken for neck masses. The physician should carefully feel for the characteristics of the lesion. If it is pulsatile, is there a symmetrical mass on the contralateral side (does it represent a prominent carotid bulb)? Is there a thrill or bruit, as in a vascular tumor? Is the mass discrete, fixed, or infiltrating surrounding structures? Are there other masses palpable nearby?

Nontender Neck Mass

In an adult older than 40 years of age, a nontender neck mass indicates neoplasm until proven otherwise. Squamous cell carcinoma commonly metastasizes to the cervical lymph nodes from the upper aerodigestive tract. In the era of HPV-related oropharyngeal cancer, cystic metastatic lymph nodes may be incorrectly identified as a branchial cleft cyst. Distant metastasis from infraclavicular sites such as the lung or abdomen may occur within the supraclavicular fossae. Thyroid carcinoma may also metastasize to the cervical lymph nodes without obviously palpable nodularity in the thyroid gland. A careful examination of the head and neck should be performed. If a primary site is identified, a biopsy of the primary tumor should be performed. If no primary site can be found, a fine-needle biopsy performed properly and read by a skilled cytopathologist is quite accurate in providing a diagnosis. An open excisional biopsy of a neck mass is performed only as a “last resort,” because it may compromise future treatment. Incisional biopsy is best avoided, given the risk of tumor seeding. Therefore, it is to be done only after repeated fine-needle aspiration is nondiagnostic and examination of the upper aerodigestive tract under anesthesia (including ipsilateral tonsillectomy and biopsies of the nasopharynx and base of tongue) fails to discover a primary site of malignancy. CT scans and MRI provide detailed information about nonpalpable pathology; these imaging methods also allow good visualization of the nasopharynx, which can be difficult to assess fully.

In the adolescent and young adult, cancer for an isolated neck mass is a less common diagnosis. A compliant patient with a neck mass <3 cm in size may be followed. Reactive lymph nodes do not always return to normal size. Certain infectious conditions may produce nontender adenopathy. A history of exposure to tuberculosis, HIV, and animal bites and scratches may be helpful. Larger and solid lesions that enlarge over time raise the suspicion of lymphoma and demand fine-needle aspiration. Fine-needle aspiration is diagnostic and can provide tissue for flow cytometry to aid in defining the subtype of lymphoma. Occasionally, a lymphoma may depend on histologic architecture, making open biopsy necessary. Cystic congenital lesions are seen most commonly among patients in this age group. Because of the thick fascial layers of the neck, differentiating cysts from solid lesions can be difficult. Ultrasound and CT or fine-needle aspiration will help make the diagnosis.

Tender Neck Mass

Inflammatory processes that lead to reactive lymphadenopathy are usually more recent in onset and shorter in

duration; they may be accompanied by fever and symptoms related to an upper respiratory tract infection, such as sore throat or congestion. Tender adenopathy that is not responsive to antibiotics may imply granulomatous infections, which may be identified through fine-needle cytopathology and culture. Useful laboratory tests include a complete blood cell count with differential, an erythrocyte sedimentation rate, and a serum test as appropriate for mononucleosis (Epstein-Barr virus), cat scratch disease (*Bartonella*), and HIV.

Clinical Presentation, Diagnosis, and Treatment

Acute and Chronic Sialadenitis

Inflammatory diseases of the salivary glands include mumps, acute suppurative **sialadenitis**, parotid abscess, chronic sialadenitis, and Sjögren's syndrome. Acute sialadenitis is a bacterial infection most frequently involving the submandibular gland. Adults are more commonly affected. Debilitated and dehydrated patients are particularly susceptible. The gland becomes hard and tender, and purulent discharge can be seen from the duct, producing a foul taste in the patient's mouth. Causative organisms include *S. aureus*, *S. pneumoniae*, and hemolytic streptococcus. Treatment includes hydration and appropriate antibiotics targeting Gram-positive organisms. Abscesses of the salivary glands are treated by incision and drainage.

Chronic sialadenitis is characterized by recurrent tender enlargements of the glands and is frequently associated with strictures or calculi involving the ductal system. These conditions can be treated with ductal dilation, removal of stones, or sialodochoplasty (reconstruction of the duct). Treatment of chronic sialadenitis is usually conservative, including sialagogues (saliva stimulants, such as sour candy), gland massage, and antibiotics. When conservative measures are unsuccessful, superficial parotidectomy or excision of the submandibular gland may be the most appropriate means of treatment.

Sjögren's syndrome is an autoimmune disease of the salivary glands and includes xerostomia, keratoconjunctivitis sicca, and connective tissue disorders. The cause of the syndrome is unknown, but most patients exhibit hypergammaglobulinemia with elevated immunoglobulin G fraction and positive SS-A, SS-B antibodies. Rheumatoid arthritis is a common characteristic of the syndrome, and antinuclear antibodies are present in 50% of the cases, with or without clinical arthritis. The diagnosis may be confirmed with a minor salivary gland biopsy, and treatment generally includes local measures to counteract xerostomia and conjunctivitis. If the salivary glands are infected, antibiotic therapy is also recommended. Patients with this syndrome should be observed for increasing size of the glands because they are at significantly higher risk for developing salivary lymphoma.

Benign Neoplasms of the Salivary Glands

Tumors of the salivary glands account for approximately 1% of all head and neck tumors, and 85% of them arise from the parotid gland. Of these, 75% are benign; in comparison, 50% of submandibular gland tumors and 30% of minor salivary gland tumors are benign. Diagnostic procedures for tumors of the salivary glands include fine-needle aspiration, sialography, scintillation scanning, CT scanning, and MRI. The introduction of CT scanning and MRI over the past 15 years and the increased use of fine-needle aspiration for tumor information have resulted in a dramatic reduction in the use of other diagnostic techniques.

Benign tumors usually display painless, slow growth and tumor mobility; they may occasionally cause secondary fibrosis or inflammation. Because of secondary infection or cystic degeneration, pain may be

present, but is not common. Minor salivary gland tumors usually occur on the palate, but may occur anywhere in the upper aerodigestive tract. They are firm, nontender, mucosally covered masses.

Approximately 80% of benign tumors are mixed tumors or pleomorphic adenomas, which tend to occur in the third and fourth decades of life and do carry a small potential risk of malignant transformation. Warthin's tumor occurs 8% of the time, primarily in the tail of the parotid gland and principally among male smokers. Treatment of these benign tumors consists of total removal of the submandibular gland or minor salivary gland, or removal of the appropriate portion of the parotid gland, while preserving the facial nerve.

The most common benign parotid gland tumor among children is the hemangioma, which usually resolves spontaneously. Surgery should be reserved for rapidly growing tumors or those that do not resolve by the time the patient has reached 2 or 3 years of age.

Lymphoepithelial parotid cysts occur frequently among patients with AIDS. These cysts may respond to laser treatment, sclerotherapy, or low doses of radiation. Surgical excision is reserved for symptomatic cysts for which other treatment methods have failed.

Malignant Neoplasms of the Salivary Glands

Malignant lesions of the salivary glands share many of the characteristics of their benign counterparts. However, certain signs and symptoms indicate malignancy: rapid growth, large size, fixation of the tumor to the overlying skin, facial pain, facial nerve dysfunction, and cervical node enlargement. Children tend to have a higher rate of malignancy than adults with salivary gland tumors.

Fine-needle aspiration allows diagnosis of malignancy in 85% to 95% of cases. Open or partial biopsy is performed only when mucosal or skin involvement is noted. Minor salivary gland biopsy may be performed if the tumor is not accessible by fine-needle aspiration. Biopsies of small tumors of the submandibular gland are best performed by removal of the gland. New lesions found in the salivary glands are staged according to the TNM system, described earlier, proposed by the American Joint Committee on Cancer.

The most common malignancy of the major salivary glands is mucoepidermoid carcinoma, followed by adenoid cystic carcinoma and acinic cell carcinoma. Each of these tumors shows a wide spectrum of biologic behavior. They are histopathologically classified into low- and high-grade tumors. Low-grade cancers usually have a favorable prognosis, grow locally, and metastasize to upper neck nodes infrequently and late in the course of the disease. High-grade cancers commonly metastasize to the neck nodes and lungs. Adenoid cystic carcinoma, the most common malignancy in all but the parotid gland, tends to have a high degree of perineural invasion. This tumor is also characterized by late distant metastasis; the 10- to 20-year survival rate is poor. Other malignant tumors of the salivary glands include adenocarcinoma and squamous cell carcinoma. The primary treatment of malignancies of the salivary glands is removal of the tumor and the involved lymph nodes, followed by radiotherapy. If possible, the facial nerve should be spared in this resection. If there is preoperative facial nerve paralysis, or obvious nerve involvement with tumor, the nerve should be sacrificed to provide adequate tumor resection. Numerous plastic surgery techniques are available to reanimate the paralyzed face, if needed.

Cervical Adenitis

Most inflammatory neck masses are inflamed lymph nodes, especially in children. Nearly every person has lymphadenitis at some point in life, most commonly during childhood; the inciting disease may be bacterial,

viral, or granulomatous. In children, concurrent viral upper respiratory tract illness is associated with swollen tender adenopathy.

Frequently, staphylococcal and streptococcal bacteria species infect the cervical nodes, requiring treatment with appropriate antibiotics. The source of initial infection is often the adenotonsillar tissue of Waldeyer's ring; however, bacterial adenitis may appear without obvious initiating sources. Posterior cervical nodes may be enlarged as a result of scalp lesions, such as those associated with head lice, or other cutaneous infections. The treatment is appropriate oral antibiotic therapy, with resolution expected in days to weeks.

Occasionally, lymphadenitis may become suppurative, particularly in infants and children. In children, a trial of intravenous antibiotics is often curative. If the suppuration becomes more superficial or fails to improve within 24 to 48 hours of antibiotic therapy, incision and drainage are appropriate. Rarely, the suppurative adenitis involves one or more of the deep jugular lymph nodes; in these cases, patients are toxemic with fever and leukocytosis, and they exhibit diffuse erythema and swelling of the lateral neck with a brawny edema. Fluctuance is not present in most cases because of the deep location of the purulence. In the adult, deep neck infections frequently result from dental pathology. CT scanning is of great benefit in diagnosing the extent of the deep neck abscess. In children, the CT scan can be misleading, indicating abscess where there is only phlegmon. Because these nodes and resultant abscesses are within the carotid sheath, careful incision and drainage through a lateral neck incision are indicated. If these potentially dangerous, deep neck abscesses are not drained adequately, the infection may tract along tissue planes into the mediastinum, with a significant additional morbidity and risk of mortality.

Granulomatous Cervical Adenitis

Cat scratch fever is a bacterial granulomatous adenitis, often occurring after exposure to or a scratch from a cat or a dog. Usually, the lymph node on the ipsilateral side of the scratch becomes enlarged and tender. Initial systemic symptoms include low-grade fever, malaise, and myalgia. The adenopathy may resolve spontaneously over months, and management is usually supportive. Antibiotics for Gram-negative infections may shorten the clinical course. If suppuration occurs, needle aspiration and, rarely, excision of the node or nodes are indicated.

Mycobacteria produce a granulomatous adenitis, usually without systemic symptoms. The majority of mycobacterial cervical infections in adults are caused by *Mycobacterium tuberculosis*. Cases involving atypical organisms, most commonly *Mycobacterium avium-intracellulare*, occur more frequently in children and are more common than tuberculous cervical adenitis. Affected patients may have a weakly positive tuberculin skin test. They often present with a nontender fluctuant mass, usually around the parotid or submandibular glands. The overlying skin develops a violaceous hue, and, if left alone, the mass will often progress to rupture and drainage. These highly resistant organisms are best treated with surgical excision of the involved nodes. Antibiotic therapy is reserved for recurrent disease or for disease that can only be partially excised to prevent development of a chronic draining fistula. Tuberculous cervical adenitis, historically known as "scrofula," is best treated with antibiotic therapy. Surgery is helpful in making the diagnosis if culture material is unobtainable through needle biopsy. Curiously, most patients exhibit no evidence of pulmonary tubercular infection.

Benign Cervical Cysts

Thyroglossal duct cysts occur as soft, painless, persistent midline neck masses (Figure 27-20). Physical examination shows that the cyst elevates on swallowing or on protruding the tongue; this occurs because the cyst or tract is tethered to the hyoid bone. The thyroid develops embryologically at the tuberculum impar at the base of the tongue and descends through the neck to its final location, creating a thyroglossal tract of tissue. Thyroglossal duct cysts are caused by failure of this cyst to obliterate. Excision is usually performed because these cysts may enlarge, become infected, or undergo malignant degeneration. Before the cyst is excised, the normal position and function of the thyroid gland should be carefully documented. On rare occasions, the cyst may contain the only functioning thyroid tissue.

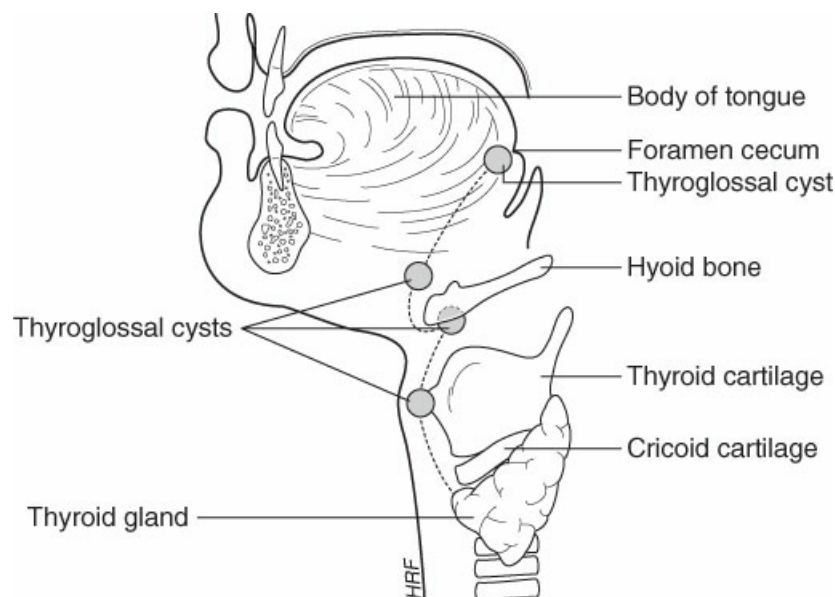

Figure 27-20 Localization of thyroglossal duct cysts. (From Lawrence PF. *Essentials of Surgical Specialties*. 3rd ed. Philadelphia, PA: Lippincott Williams & Wilkins; 2007.)

Branchial cleft anomalies arise from a failure of the embryologic cervical sinus of His to obliterate during fetal development. Branchial anomalies can involve the first through fourth arches but most commonly involve the second branchial arch. They usually present as persistent, painless (unless infected) cysts just anterior to the middle third of the sternocleidomastoid muscle. They may also be seen as sinuses or fistulae. These cysts may occur in a patient of any age; however, fistulae and sinuses usually occur during infancy, and cysts commonly occur during the second and third decades of life. A second branchial arch anomaly classically courses superiorly between the internal and external carotid arteries, superior to the hypoglossal nerve. The tract of the second branchial cleft begins in the central cleft of the pharyngeal tonsil and courses above the hypoglossal nerve between the internal and external carotid arteries, and out to the skin of the lower third of the neck, anterior to the sternocleidomastoid muscle. These masses or tracts are subject to recurrent infection, usually in conjunction with an upper respiratory tract infection. Surgical excision of the cyst, the fistula tract, or both is recommended during a quiescent period. See Table 27-11 for a comparison of thyroglossal duct cysts and branchial cleft cysts.

TABLE 27-11 Thyroglossal Duct Anomalies versus Branchial Cleft Anomalies

	Thyroglossal Duct Anomalies	Branchial Cleft Anomalies
Presentation	Cysts/sinuses/fistulae	Cysts/sinuses/fistulae/cartilaginous rests
Age	Most present in childhood or in early adult life	Commonly present in young adults
Histology	Usually lined by stratified squamous epithelium or pseudostratified columnar epithelium with mucus-secreting glands	Lined by squamous or columnar epithelium and often have lymphoid tissue
Anatomic location	Almost always in the midline, from the tongue base to the thyroid isthmus; when adjacent to the thyroid cartilage, may lie slightly to one side of the midline	Lateral along the anterior border of the sternocleidomastoid, anywhere from the angle of the mandible to the clavicle
Physical	Cyst moves upward not only on swallowing but also on protrusion of the tongue, because it is attached by the tract remnant to the foramen cecum	Not so
Clinical	Cyst does not have a sinus opening to the skin unless infection has resulted in spontaneous drainage or an incomplete excision or incision and drainage procedure has previously been performed	Sinuses present as cutaneous openings marked by skin tags or subcutaneous cartilaginous remnants
	Discharges mucus	Nonpurulent drainage (before infection) cysts contain a yellow fluid, which on microscopy is rich in cholesterol, hence they do not transilluminate
Origin	Thyroglossal fistula is never congenital; it follows infection or inadequate removal of a thyroglossal cyst	Congenital
	Characteristically, the cutaneous opening of a thyroglossal fistula is drawn upward on protrusion of the tongue	Not so
Risk	Infection	Infection
	Malignant potential of the dysgenetic thyroid tissue	
Treatment	Sistrunk's operation	McFee step-ladder technique
Differential diagnosis	Dermoid inclusion cyst	Pathologic lymph nodes
	Pathologic lymph nodes	
	Cervical thymic cysts	
	Bronchogenic cysts	
	Ectopic thyroid tissue	

Table courtesy of Mohammed I. Abmed, MBBS, MS (Surgery).

Dermoid cysts, like thyroglossal duct cysts, are soft, painless, persistent midline neck masses occurring during the first or second decade of life. Unlike thyroglossal duct cysts, however, they do not elevate with swallowing because they are not attached to the hyoid bone and they are often found superficial to the strap musculature. Pathophysiologically, they are developmental anomalies involving pluripotential embryonal cells that become isolated and subsequently undergo disorganized growth. They are composed of ectoderm and mesoderm and often contain hair follicles, sweat glands, and sebaceous glands. The treatment of choice is complete surgical excision.

Lymphangioma and Hemangioma

Lymphangioma and hemangioma are pathologically similar; **hemangiomas** contain blood-filled channels, and **lymphangiomas** contain lymph-filled channels. These lesions are classified as capillary, cavernous, or mixed.

Cystic hygromas are soft, painless, often very large multiloculated masses that are usually evident at birth or occur during the first year or two of life. These masses are cavernous lymphatic malformations that can occur anywhere in the body but are most common in the posterior triangle of the neck. They often enlarge during upper respiratory tract infections. When allowed to enlarge massively, they may compress the larynx, the trachea, or the esophagus. These masses are unencapsulated arcades of disorganized, thinly lined, fluid-filled spaces that often surround vital nerves and blood vessels, making excision difficult. Before the lesions are excised, MRI scanning should be performed to delineate their extent and to rule out thoracic involvement. Complete surgical excision, although desirable, should not sacrifice important neurovascular structures. With large hygromas, multiple excisions are likely to be necessary over the course of the first several years of life.

Congenital hemangiomas, usually easily diagnosed, are developmental abnormalities present at birth. They appear as bluish masses in the oral cavity, the pharynx, the parotid gland, or the neck, and they generally increase in size when the infant cries or strains. Because most hemangiomas regress spontaneously by the time the patient reaches 5 years of age, a conservative approach is warranted. Laser surgery or excision may be beneficial when hemangiomas do not resolve. Steroids have also been used with varying degrees of success. Cutaneous hemangiomas of the head and neck are sometimes associated with hemangiomas of the airway, particularly of the subglottis. This diagnosis should always be considered in an infant with breathing difficulties and known facial hemangioma. Subglottic hemangioma can often be treated with a carbon dioxide laser or medical therapy in the form of β blockers.

Other Benign Neoplasms

Typically, benign neoplasms are slow-growing, nontender neck masses that are often present for a number of years. Lipomas are common asymptomatic mobile soft masses located in the subcutaneous tissues or the deeper spaces of the neck; they are usually quite characteristic on physical examination and may occasionally arise intramuscular. Lesions that enlarge or that are troublesome to the patient are excised. Neurogenic tumors consist primarily of schwannomas and neurofibromas. They arise from the peripheral nerve sheath of cranial nerves (e.g., the vagus or glossopharyngeal nerve) or from the cervical sympathetic chain. They usually occur as solitary lesions in the neck. Of the two neurogenic tumors, schwannomas are the more clinically benign. Because the individual nerve axons drape around the tumor, nerve-sparing excision should always be attempted. Neurofibromas are more difficult to treat because nerve fibers pass through the tumor rather than around it. Removing the tumor thus requires sacrificing the involved nerve. Patients with multiple neurofibromas should be suspected of having neurofibromatosis (von Recklinghausen's disease).

Malignant Tumors

Malignant lymphomas are the most common neoplastic neck mass among children and young adults, accounting for >50% of cases. The masses may be bilateral, are usually nontender, and solid without significant central necrosis. Other signs and symptoms of lymphoma include hepatosplenomegaly, abnormal chest radiograph with hilar adenopathy, and weight loss. Lymphomas are classified as Hodgkin's or non-Hodgkin's. The nodular sclerosing histologic type of Hodgkin's disease is the most common and is often

localized to the cervical and upper mediastinal lymph nodes. Pathologic confirmation is mandatory, and this is usually the only role played by surgery in treating this condition. Treatment generally consists of chemotherapy, irradiation, or both.

Rhabdomyosarcoma, usually the embryonal form, is the most common solid primary tumor of the neck in children. This lesion was once considered universally fatal, but the combined treatment of surgery, radiation, and chemotherapy has significantly improved survival rates.

Squamous cell carcinoma is the type of cancer that most commonly metastasizes to the neck; the primary site is usually in the upper aerodigestive tract. The mucosa of the upper aerodigestive tract should be carefully examined during a search for the primary tumor site. A chest radiograph should be obtained to check for lung metastasis and rule out the lung as a primary tumor site, particularly for supraclavicular masses. A CT scan or MRI can help determine the extent of large masses and their relation to the base of the skull, the prevertebral fasciae, and the carotid artery. Recently, positron emission tomography (PET) scanning has become popular for evaluating tumor extent and metastasis and even for identifying unknown primary site location. PET scanning utilizes a radiolabeled glucose molecule that is injected into the patient. The glucose is “taken up” by rapidly dividing cells (either due to inflammation or malignancy), therefore concentrating the radio isotope so that it can be identified on scanning. Fine-needle aspiration can often be used as part of the early evaluation to confirm the cytology. Treatment for the primary tumor site generally consists of irradiation, surgery, or both, depending on the site and size; neck dissection is performed to remove the nodal contents of the anterior and posterior triangles of the ipsilateral neck. For 5% to 10% of patients with metastatic squamous cell cancer of the neck, no primary tumor can be identified by examination or endoscopy. Treatment for these patients consists of modified radical neck dissection with possible irradiation treatment of the most likely primary tumor site. For 30% of these patients, the primary tumor will manifest itself within 2 years, making regular surveillance imperative.

Cancer metastatic to the neck from more distant sites—such as the lung, kidney, or gut—is usually treated with radiotherapy or chemotherapy. Melanoma metastatic to the neck will usually require neck dissection. Adjuvant postoperative radiotherapy for cervical melanoma metastasis may also be beneficial although potentially less so than in other head and neck malignancies. Metastatic thyroid cancer may first be seen as a nodal metastasis. See Chapter 19 for a discussion of thyroid malignancy.

The Surgical Airway

The indications for a surgical airway are listed in Table 27-12. In most instances, a tracheotomy is performed in a controlled, planned procedure.

TABLE 27-12 Indications for Tracheotomy

Bypass upper airway obstruction

Expect prolonged ventilatory dependence (usually over 2 wk)

Allow direct access for irrigation and suctioning of the airway (pulmonary toilet)

Prevent chronic aspiration

Reduce the dead space to overcome in patients with poor ventilatory effort or central nervous system depression

Cricothyrotomy

In cases of acute airway obstruction, when attempted orotracheal intubation fails, the fastest, safest surgical airway is a **cricothyrotomy**. The technique involves making a vertical skin incision directly over the cricothyroid membrane. The cricothyroid membrane is incised horizontally, opening the airway to allow the insertion of an available endotracheal tube. In young children, this is not possible, and the airway is best entered between the cricoid and the first tracheal ring (see Figure 27-14). Because there is a higher incidence of subglottic stenosis associated with cricothyrotomy, prompt conversion to a tracheostomy is prudent if the airway is needed longer than a few days. See Chapter 9 for further information.

Tracheotomy

Tracheotomy is the act of cutting the trachea to create an airway that bypasses the upper aerodigestive tract and assists with pulmonary hygiene. The hole, or stoma, connecting the trachea to the skin is known as a “tracheostomy.” After the tracheotomy is created, an appropriately sized tracheotomy tube is inserted. In the patient with a tracheostomy tube, the nasal functions of warming and humidifying air are lost. Humidified air and frequent suctioning are important, especially in the early postoperative period, to keep the secretions from drying and creating mucous plugs in the airway. Potential early complications of tracheostomy are bleeding, pneumothorax, accidental decannulation, false passage into the mediastinum, and cardiac arrest. Late complications include peristomal or tracheal granulation tissue formation with bleeding and airway obstruction, persistent tracheocutaneous fistula following decannulation, tracheal stenosis, tracheoinnominate fistula, and tracheoesophageal fistula.

SUGGESTED READINGS

- Baugh RF, Basura GJ, Ishii LE, et al. Clinical practice guideline: Bell’s Palsy executive summary. *Otolaryngol Head Neck Surg.* 2013;149(5):656–663
- Rackley T, Palaniappan N, Owens D, et al. Adjuvant treatment decisions for oropharyngeal cancer – is it time for a change? *Clinic Otolaryngol.* 2014;39(5):316–321
- Rosenfeld RM, Piccirillo JF, Chandrasekhar SS, et al. Clinical practice guideline (update): Adult Sinusitis Executive Summary. *Otolaryngol Head Neck Surg.* 2015;152(4):598–609
- Rosenfeld RM, Shin JJ, Schwartz SR, et al. Clinical Practice Guideline: otitis media with effusion (Update). *Otolaryngol Head Neck Surg.* 2016;154(1 suppl):S1–S41.

Sample Questions

Questions

Choose the best answer for each question.

1. A 71-year-old man describes acute onset of the room spinning when as he rolled over to awaken this morning. The symptoms lasted a few minutes and then dissipated with rest. He describes a similar episode when he looked up to grab something off of the shelf before coming into the

- emergency room (ER). He denies any headaches, weakness, fevers, or recent viral illness. This happened once before 10 years ago and got better on its own. Aside from clinical history, what is the next best step to secure the diagnosis?
- A. MRI of the brain with contrast.
 - B. Romberg test.
 - C. Visual acuity test.
 - D. Dix-Hallpike maneuver.
 - E. CT of the head with contrast.
2. A 55-year-old man presents with right complete facial paralysis that started 2 days ago. He describes some right-sided ear pain that then proceeded with gradual and now complete immobility of his right face. He denies any headaches, visual changes, or peripheral weakness. This has never happened before. What is the best treatment for this patient and when should it be implemented?
- A. Oral steroids, within 2 weeks of symptom onset
 - B. Oral steroids, within 72 hours of symptom onset
 - C. Oral steroids with an antiviral, within 72 hours of symptom onset
 - D. Oral steroids with an antiviral, within 2 weeks of symptom onset
 - E. Antiviral alone, within 72 hours of symptoms onset
3. A 30-year-old man presents with several months of right ear malodorous drainage and some muffled hearing. He denies fevers, headaches, or facial weakness. He reports having a lot of ear infections as a child. Examination of his right ear demonstrates a white cheesy material on the tympanic membrane with some adjacent pink fleshy tissue. What is the next best step in the diagnosis of this patient's condition?
- A. CT of the temporal bone without contrast
 - B. CT of the temporal bone with contrast
 - C. MRI of the internal auditory canals with contrast
 - D. MRI of the internal auditory canals without contrast
 - E. Audiogram.
4. A 5-year-old child presents with muffled hearing for 1 month. He is otherwise healthy and developing normally. Communication skills are not impaired. Examination shows bilateral middle ear effusions. What is the next best step in managing this patient?
- A. Myringotomy
 - B. Myringotomy with tympanostomy tube placement
 - C. Antibiotics
 - D. Observation
 - E. CT of the temporal bones
5. A 13-year-old boy has presented to the ER a few times over the last 3 months with nosebleeds. He

denies any trauma but says they happen spontaneously and always come from the left side. He denies any fevers, headaches, or weight loss. He says his sense of smell is normal, but he does have some difficulty breathing through his left nostril sometimes. What is the next best step in the workup of this patient's problem?

- A. CT of the sinus with contrast
- B. CT of the sinus without contrast
- C. Angiogram
- D. Incisional biopsy
- E. Nasal endoscopy

Answers and Explanations

1. Answer: D

The Dix-Hallpike maneuver begins with the patient sitting upright. The head is turned 45° to one side and the patient is then placed supine rapidly with the head slightly extended and the ear toward which the patient is turned is facing down. The patient is observed for nystagmus for 30 seconds, then brought back upright and observed for another 30 seconds. When paroxysmal vertigo and nystagmus are resulting from posterior canal dysfunction (most common), one would observe down beating nystagmus that fatigues with time. A brain MRI or head CT would be indicated if the patient's symptoms are more intractable and suggest a central origin or if the patient has signs suggestive of a possible stroke or mass lesion. The Romberg test is a test of balance resulting from proprioception, vestibular function, and vision. It can be impaired in vitamin deficiencies and peripheral neuropathies. Visual acuity test would not help narrow the diagnosis. For more information on this answer, please see the section on Vestibular Pathology.

2. Answer: B

This patient has an apparent right-sided Bell's palsy. Oral steroids should be initiated as soon as possible, preferably within 72 hours of symptom onset. Two weeks would be too long to wait. Clinical practice guidelines no longer recommend an antiviral. For more information on this answer, please see the section on Diseases of the Facial Nerve.

3. Answer: A

This patient has a right ear cholesteatoma. Definitive diagnosis occurs with excision, but before that, one would need a CT of the temporal bone without contrast to best characterize the lesion and the extent to which it has involved the middle ear and temporal bone. CT of the temporal bone is performed with contrast if the patient demonstrates signs of a complicated otomastoiditis such as swelling over the mastoid, malaise and altered mental status, or meningismus. MRI of the internal auditory canals is best for ruling out a lesion in the cerebellopontine angle such as a vestibular schwannoma. Audiogram will be necessary before any surgical intervention, but it is not the next best step. For more information on this answer, please see the section on Cholesteatoma.

4. Answer: D

This is a child not at risk for communication or developmental delay who has OME for at least 1 month. Nearly 90% of children will have resolution of their OME by 3 months. As such, it is prudent to continue observation in this child. Myringotomy with or without tympanostomy tube would be indicated if the child had hearing loss and was at risk for communication and developmental delay, such as a child with Down syndrome. Antibiotics are not indicated as OME is defined by a lack of infection. Imaging at this stage is not warranted. For more information on this answer, please see the section on Otitis Media.

5. Answer: E

This patient is demonstrating a classic case of juvenile nasopharyngeal angiofibroma, which typically occurs in adolescent males. Although imaging plays an important part in the diagnosis and treatment planning for these patients, there is no substitute for taking a look in the nose via nasal endoscopy and seeing the lesion directly. Additionally, nasal endoscopy does not require any radiation and can be performed easily at bedside. Angiogram would be performed preoperatively because these lesions are routinely embolized prior to surgery. Incisional biopsy would not be advised because this can lead to severe hemorrhage. For more information on this answer, please see the section on Epistaxis.

Orthopedic Surgery: Diseases of the Musculoskeletal System

John J. Murnaghan and Justin Siebler

The musculoskeletal system is composed of connective tissue of mesodermal origin. Bones, joints, muscles, tendons, ligaments, and aponeurotic fascia constitute 70% of total body mass. Although disorders of the musculoskeletal system do not usually affect longevity, they frequently interfere with the quality of life and consume a significant portion of U.S. health care resources. Musculoskeletal problems are the second most frequent cause of visits to a physician and are second in the consumption of health care dollars. Forty percent of emergency room visits are related to musculoskeletal problems. It is estimated that **osteoporosis** affects more than 20 million postmenopausal women and that associated hip fractures occupy almost 20% of surgical hospital beds. Back pain is the most common cause of time lost from work and disability in patients younger than 45 years. The annual cost of treatment and compensation for back conditions is greater than \$14 billion. These statistics make it clear that a working understanding of the musculoskeletal system is necessary to all physicians, especially those who practice primary care.

TRAUMA

FRACTURES, SUBLUXATIONS, AND DISLOCATIONS

A fracture is a break or loss of structural continuity in a bone. In a subluxation, the normally **apposing** joint surfaces are partially out of contact (Figure 28-1A). In a dislocation, those surfaces are completely out of contact (see Figure 28-1B). Joint subluxation may be a transient phenomenon in which the joint surfaces approach dislocation but reduces spontaneously.

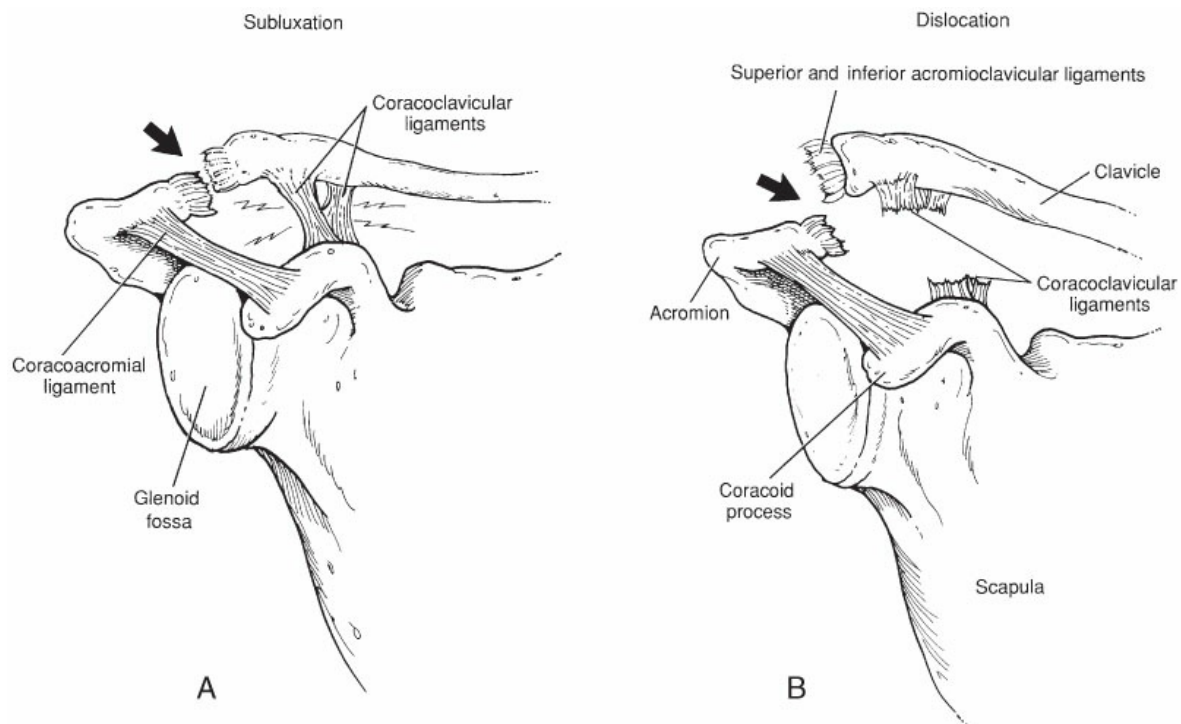

Figure 28-1 A, Subluxation is a partial displacement of apposing joint surfaces. This phenomenon may be transient and reduce itself. B, Dislocation is complete displacement of apposing joint surfaces. A reduction maneuver is often needed to restore joint alignment. (Modified with permission from Rockwood C, Green D. *Fractures in Adults*. 3rd ed. Philadelphia, PA: JB Lippincott; 1982:1193.)

Fractures

Description

Knowledge of the accepted fracture nomenclature allows for communication between medical colleagues and may affect decision making. It is essential to describe fractures in a precise and detailed manner. Fractures are described according to type, site, pattern, amount of displacement, and angulation. In children, injuries can affect the growth plate and are described according to the **Salter-Harris classification**.

Type

Fractures are either **open** or **closed**. A fracture is open when there is a break in the surrounding skin or mucosa that allows the fracture to communicate with the external environment. Although most open fractures are obvious to cursory inspection, others, such as pelvic fractures, may communicate with the rectum or vagina and are discovered only in the course of a thorough physical examination. All open fractures are, by definition, contaminated and require emergency treatment to prevent infection. A fracture is closed when the skin or overlying mucosa is intact.

Fractures usually are the result of a single forceful impact. However, repeated submaximal stress can produce microscopic fractures, which, if not allowed to heal, will coalesce into a **stress fracture**. Stress fractures are frequently seen in army recruits or in insufficiently conditioned patients who participate in vigorous athletic training routines. A fracture produced by minimal trauma through abnormal bone is termed a **pathologic fracture**. Pathologic fractures occur in bone that is weakened by metabolic bone diseases (e.g.,

osteoporosis) or in bone weakened by primary or metastatic tumors.

Site

When describing the location of a fracture, the bone affected is identified, as well as the specific site involved, such as the proximal or distal **epiphysis**, **metaphysis**, or **diaphysis** (Figure 28-2). A fracture in the epiphyseal region suggests intra-articular fracture extension that would violate the joint surface and could result in traumatic arthritis. By convention, the diaphysis of a long bone is described in thirds: proximal, middle, or distal (Figure 28-2). Fracture location has implications for healing and treatment. Fractures of metaphyseal or cancellous (spongy) bone with a rich blood supply and high bone turnover rates usually heal quite rapidly. In contrast, cortical, diaphyseal bone heals more slowly. Diaphyseal fractures, therefore, require lengthier periods of stress protection by immobilization or protection from weight bearing.

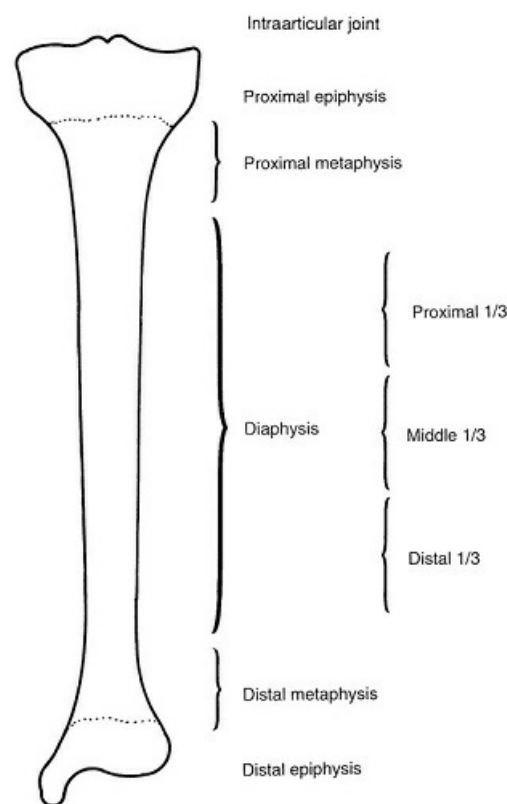

Figure 28-2 Anatomic regions of a long tubular bone. (From Lawrence PF. *Essentials of Surgical Specialties*. 3rd ed. Philadelphia, PA: Lippincott Williams & Wilkins; 2007.)

Pattern

The fracture pattern suggests the type and amount of kinetic energy imparted to the bone. A transverse fracture (Figure 28-3A) is a low-energy injury, usually the result of either a direct blow to a long bone or a ligament avulsion. A “nightstick” fracture is a transverse fracture of the ulna that occurs when the forearm receives a direct blow. Stress and pathologic fractures usually have a transverse pattern. Spiral or oblique fractures (see Figure 28-3B and C) result from a rotatory, twisting injury. These fractures have a tendency to displace and shorten after reduction and immobilization. A fracture with more than two fragments is termed comminuted or multifragmented. The middle fragment may be triangular and is called a butterfly fragment

(Figure 28-4A); when cylindrical in configuration, it is described as segmental (Figure 28-4B). Comminuted fractures occur as a result of larger forces and imply greater degrees of damage to the intramedullary blood supply to the bone and surrounding soft tissues, which may compromise the healing of one or both fracture sites. An impacted fracture (Figure 28-5A; also see Figure 28-15) is commonly seen in metaphyseal bone, such as with femoral neck, distal radius, or tibial plateau fractures. These are low-energy injuries in which two bone fragments are jammed together. A compression fracture signifies that trabecular or cancellous bone is crushed; it often occurs in vertebral bodies (Figure 28-5B). Although most bone fractures are complete, an incomplete buckling of only one cortex is seen in children and is known as a greenstick fracture (Figure 28-6).

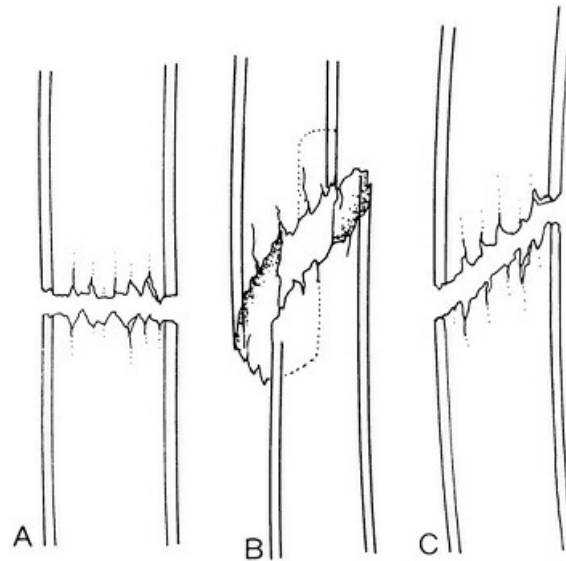

Figure 28-3 Common fracture patterns. A, Transverse fracture. B, Spiral fracture. C, Oblique fracture. (From Lawrence PF. *Essentials of Surgical Specialties*. 3rd ed. Philadelphia, PA: Lippincott Williams & Wilkins; 2007.)

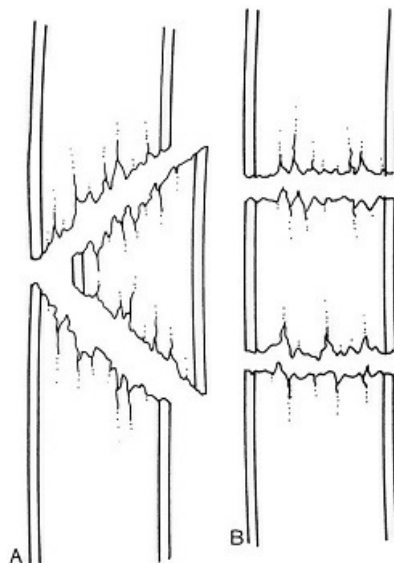

Figure 28-4 Comminuted fractures. A, Triangular butterfly fragment. B, Cylindrical segmental fracture. (From Lawrence PF. *Essentials of Surgical Specialties*. 3rd ed. Philadelphia, PA: Lippincott Williams & Wilkins;

2007.)

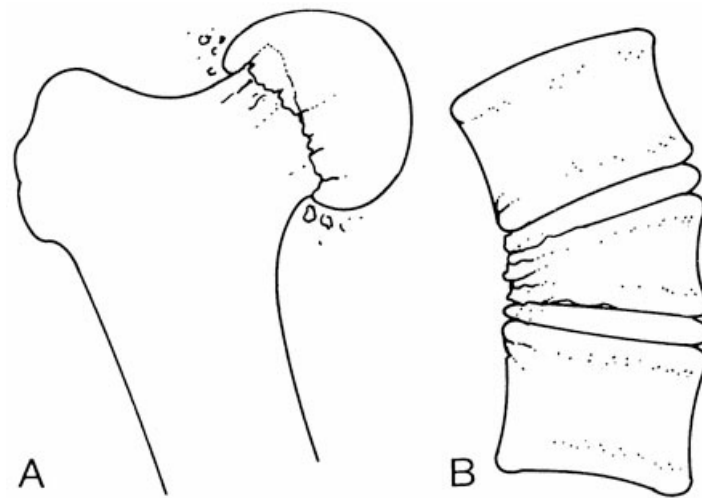

Figure 28-5 A, Impacted femoral neck fracture. B, Anterior compression fracture of vertebral body. (From Lawrence PF. *Essentials of Surgical Specialties*. 3rd ed. Philadelphia, PA: Lippincott Williams & Wilkins; 2007.)



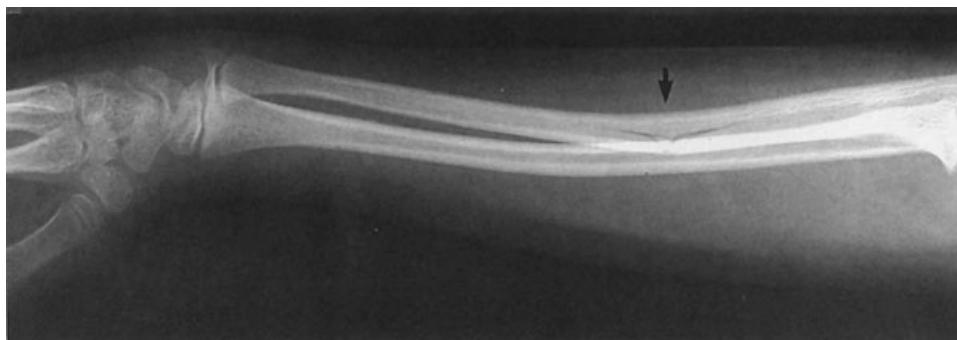

Figure 28-6 Greenstick fracture of the ulna in which only one cortex is broken (arrowed with its apex anterior). The fracture must be completed (the other cortex broken) to prevent angular deformity. Greenstick fractures typically occur in children whose bones are more plastic and less brittle than those of adults. (From Lawrence PF. *Essentials of Surgical Specialties*. 3rd ed. Philadelphia, PA: Lippincott Williams & Wilkins; 2007.)

Displacement

Fractured bone fragments may be displaced by the force of an injury, gravity, or muscle pull. Displacement is described in terms of distance or bone diameters in the anterior–posterior (AP), medial–lateral, and length (either shortening or distraction).

Displacement is measured in both the mediolateral (coronal) and the anteroposterior (sagittal) planes. The position of the distal fragment is always named relative to the proximal fragment. This naming convention is helpful, because most fractures are aligned by reducing the displaced distal fragment to the proximal one. Fracture displacement is customarily quantified as a percentage (Figure 28-7). This description can be misleading because 50% posterior (Figure 28-7B) and 50% lateral displacement (Figure 28-7A), may, when viewed in three dimensions, represent only 25% bone apposition (Figure 28-7C). Angulation is the relationship between the long axis of the distal fragment to the long axis of the proximal fragment. It may be

described by one of two conventions. In the first convention, the direction to which the distal fragment is inclined is identified (Figure 28-8). In the second convention, the location of the fracture angle apex is described. Reference to either the distal fragment or apical angulation should be mentioned in reports of fracture alignment. For example, in Figure 28-8, the distal fragment is inclined in the posterior and lateral directions, or the fracture apex is angled anteromedially.

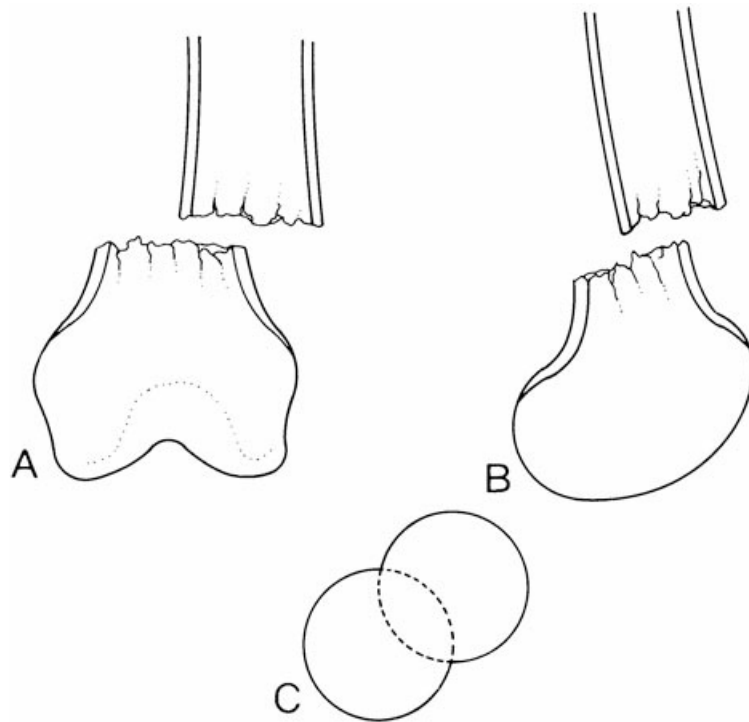

Figure 28-7 Fracture displacement. **A**, The anterior-posterior (AP) view shows approximately 50% lateral displacement of the distal fragment. **B**, The lateral view shows 50% posterior displacement of the distal femur. **C**, Additively in three dimensions, the amount of bone apposition is approximately 25%, an amount that is underestimated by either view (**A** or **B**) in isolation. (From Lawrence PF. *Essentials of Surgical Specialties*. 3rd ed. Philadelphia, PA: Lippincott Williams & Wilkins; 2007.)

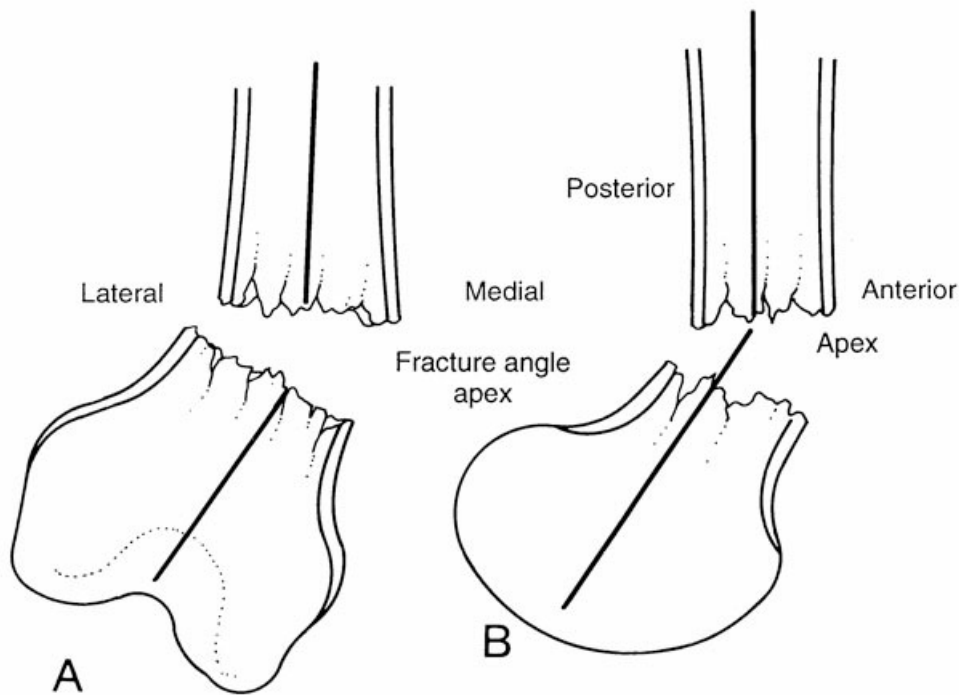

Figure 28-8 **A**, On the anterior–posterior view (coronal plane), the distal fragment is angulated laterally, and the fracture angle apex is medial. **B**, On the lateral view (sagittal plane), the distal fragment is angulated posteriorly, and the angle apex is anterior. (From Lawrence PF. *Essentials of Surgical Specialties*. 3rd ed. Philadelphia, PA: Lippincott Williams & Wilkins; 2007.)

The terms **varus** and **valgus** are also used in the descriptions of fractures and limb deformity. These terms refer to the direction of an angular deformity in relation to the midline of the body. If the deformity apex is pointed away from the midline (Figure 28-9A), the term **varus** is used. If the deformity apex is directed toward the midline (Figure 28-9B), it is called **valgus**. Thus, bowlegs in which the deformity apex at the knee (genu) is away from the midline are called **genu varum**, whereas knock-knees are called **genu valgum**.

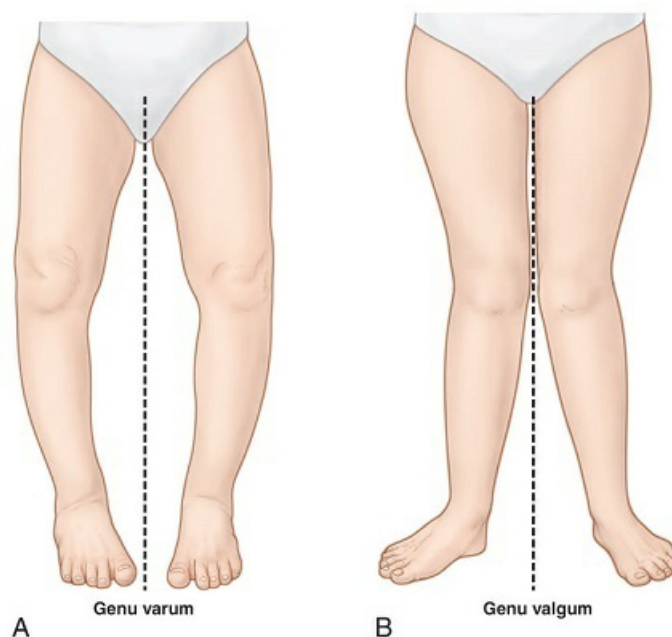

Figure 28-9 The terms *varus* and *valgus* refer to the relation of a deformity to the midline of the body. A, Genu varum, or bowlegs, occurs when the deformity apex is pointing away from the midline. B, Genu valgum, or knock-knees, occurs when the deformity apex is directed toward the midline; it is called valgus. In knock-knees, the knee resembles the letter L, which is a helpful mnemonic in distinguishing between these confusing terms.

Fracture apposition, angulation, and shortening are quantified in percentage, degrees, and centimeters, respectively, from radiographs. Rotation describes angular shifts around the long axis of the bone. It is best judged clinically. Rotational deformity is expressed by identifying the position of the distal fragment as it relates to the proximal one. For example, if the foot is twisted outward, the fracture is externally rotated.

The Salter-Harris Classification of Growth Plate Fractures

In children, the growth plate (physis) is the growing zone of cartilage situated between the epiphysis and the metaphysis of long bones. Cartilage is weaker than bone, and thus it is a common site of injury. The Salter-Harris classification of growth plate injuries is descriptive, is generally recognized, and has important prognostic implications (Figure 28-10).

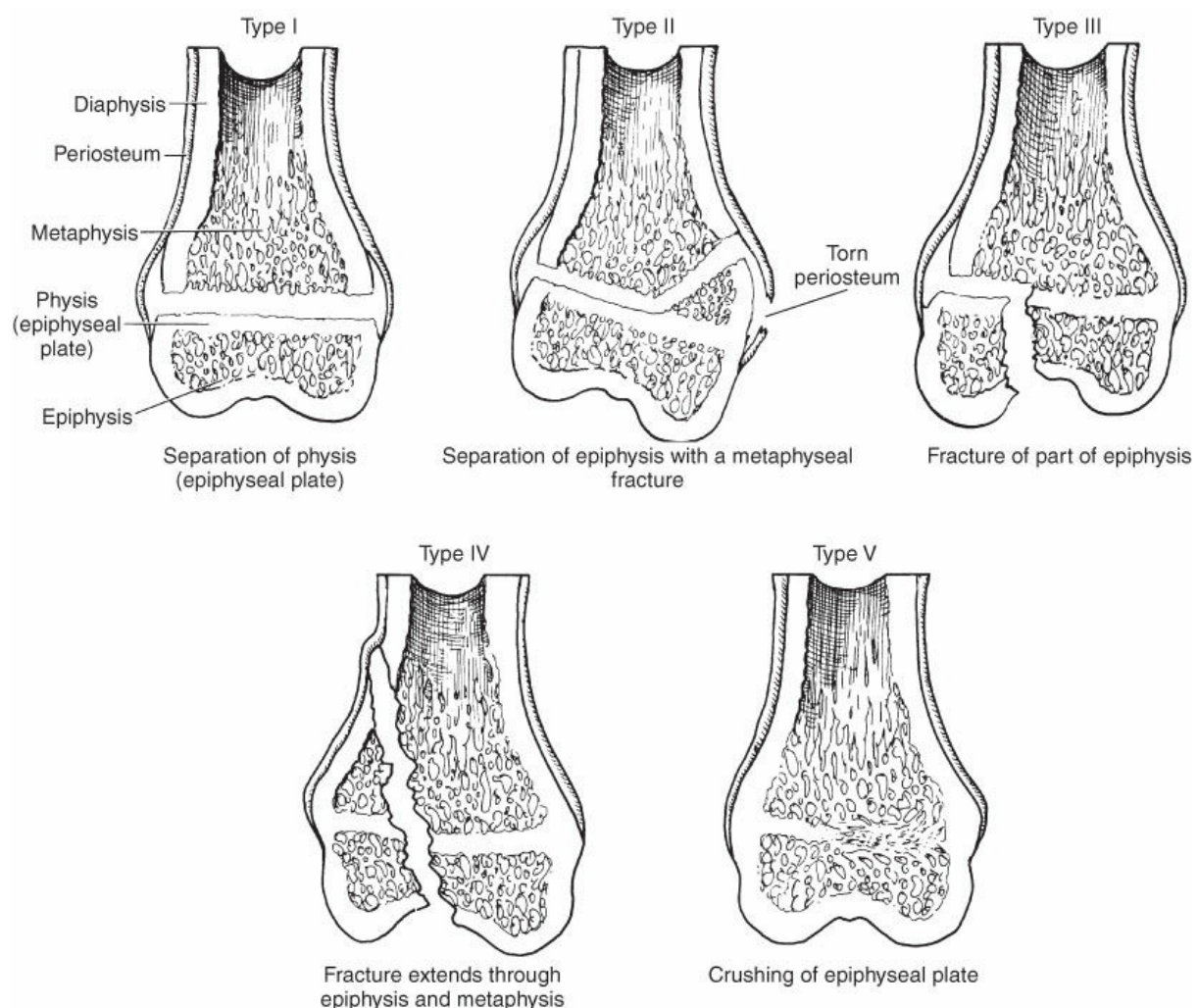

Figure 28-10 Salter-Harris classification of pediatric growth plate fractures. The greater the classification

number is, the more violent the injury is to the epiphyseal plate and the greater the risk is for long bone growth and healing problems. (Reprinted with permission from Rang MC. *Children's Fractures*. 2nd ed. Philadelphia, PA: JB Lippincott; 1983.)

The Salter-Harris type I fracture is a separation of the epiphysis from the metaphysis (Figure 28-10). If the periosteum is not torn, the fracture remains undisplaced. In this injury, there is tenderness over the growth plate. The Salter-Harris type II fracture passes through the growth plate and exits through the metaphysis. This fracture is due to a bending movement that tears periosteum on the side opposite the triangular metaphyseal fragment. In a Salter-Harris type III injury, the fracture extends from the growth plate through the epiphysis to enter the joint. This fracture is intra-articular and requires a perfect reduction to avoid arthritic sequelae. The Salter-Harris type IV fracture line extends from the metaphysis through the growth plate cartilage into the epiphysis. This fracture pattern is also intra-articular. These fractures must be operatively fixed to prevent nonunion and joint surface incongruity. Salter-Harris types III and IV fractures have the highest incidence of growth disturbance if not properly managed. A Salter-Harris type V fracture involves a crushing of the epiphyseal growth plate. These injuries may not be apparent on radiographs and are therefore difficult to identify prospectively. The type V injury causes a bony bar to replace the injured section of the growth plate, which will result in asymmetrical, angular growth.

Growth plate injuries, no matter how trivial, have the potential to cause growth disturbance of the involved long bone. The larger Salter-Harris numbers represent greater degrees of injury to the growth plate. Consequently, the type IV fracture has a poorer prognosis and higher incidence of growth disturbance than the type I injury. The possibility of a growth disturbance requires that all growth plate fractures be followed radiographically for at least 1 year after injury.

Evaluation of Patients with Musculoskeletal Trauma

The patient usually has a history of injury, although in pathologic fractures the injury may be minimal. In children, either a limp or the refusal to use an extremity suggests a possible fracture. Symptoms of musculoskeletal injury include pain, swelling, and deformity. Bony tenderness, crepitus, or deformity strongly suggests a fracture. The examiner should inspect the extremity circumferentially for small puncture wounds. Vascular integrity (pulses, capillary return) and neurologic status (sensory, motor, and reflex functions) must be assessed and documented. Active motion of articulations distal to the fracture site implies an element of soft tissue integrity and neurologic function. The two most important clinical features of the fracture (whether it is open or not and whether the neurovascular status is compromised) are determined by clinical examination before x-ray films are obtained.

A complete radiologic evaluation includes the following:

1. Two views of the affected bone or joint at right angles to each other must be taken. Because fractures occur in three dimensions, a single radiographic view will not permit an accurate description (i.e., displacement and angulation) of the injury (see Figure 28-7). Two views taken perpendicular to each other, usually an AP and a lateral view, meet these requirements.
2. The joint above and the joint below the injured area must be visualized. It is not uncommon for a knee injury or hip fracture to be associated with a fracture of the femoral shaft.

3. Known injury associations warrant special radiographic examination. Cervical spine radiographs are mandatory in all patients with facial and head injuries; hip dislocations are associated with high-energy injuries to the knee. Fractures of the axial skeleton (spine and pelvis) occur with injuries to the thoracic, abdominal, or pelvic viscera, as well as neural structures.
4. If a fracture is not evident radiographically but is suspected clinically (e.g., scaphoid fracture), the patient will not be harmed if the extremity is immobilized and reassessed. Repeated radiographs, stress views, or other imaging techniques—such as bone scan, computed tomography (CT), or magnetic resonance imaging (MRI)—may be needed to establish the diagnosis.

Although rare, trauma patients with long bone fractures are prone to fat embolism. Clinical examination should watch for petechiae in conjunction with alteration of mental status. Patients are often dyspneic and have low oxygen saturation. Chest x-ray films reveal diffuse opacification without focal findings. Fat embolism syndrome is a clinical diagnosis because there is no specific laboratory finding. Treatment is supportive and in severe cases may require intubation and positive pressure ventilation with up to 100% O₂.

Principles of Fracture Management

A patient with a fracture should be initially managed as a trauma patient (see Chapter 9) with life-threatening conditions treated first. All musculoskeletal injuries must be splinted in the field, and splints should remain in place whenever the patient is transported. Splinting prevents fracture motion, thus minimizing further damage to the surrounding soft tissues (nerves, blood vessels, and muscle; see Figure 28-16), limits blood loss, and decreases the pain of injury. Proper splinting requires that the joint above and the one below the fracture site be immobilized. Similarly, with a dislocation, the bone above and the bone below the joint should be splinted. It is essential to check the integrity of neural and vascular structures distal to any fracture site. Repeat evaluation of these clinical exam findings should be performed after any reduction or manipulations of the fractured extremity.

All open fractures are considered contaminated with bacteria, and treatment is aimed at preventing subsequent infection. The wound is examined once, covered with a sterile dressing, and the extremity is splinted. Tetanus prophylaxis is administered if necessary (see Chapter 8) and antibiotic treatment initiated. Intravenous first-generation cephalosporin is used for mildly contaminated wounds. Extensive open wounds or those that occurred in barnyards should receive an aminoglycoside and metronidazole (Flagyl) in addition. If needed, surgical debridement and irrigation is usually performed in the operating room under general anesthesia. All tissue layers are examined, foreign material and devitalized tissue are removed, and the wound is copiously irrigated. The severity of the wound determines the closure technique: primary versus orthoplastics soft tissue reconstruction; however, not until a clean healthy wound is achieved can fracture treatment be performed.

Fracture management requires knowledge of the stages of fracture healing (Table 28-1). The two principles of fracture care are obtaining a reduction and maintaining this reduction until the bone heals while preserving the bone's blood supply.

TABLE 28-1 Stages of Fracture Healing

Hematoma formation (immediate)
Inflammation and cellular proliferation (hours to weeks)
Soft callus formation (2 d–6 wk) Chondrogenic and osteogenic cell proliferation; formation of woven or fibrous bone
Hard callus formation (10 d–4 mo) Consolidation; transformation of woven bone to lamellar bone
Bone remodeling (2–24 mo) Callus remodeling and resorption, with reconstitution of the medullary cavity

Reduction

Fracture deformity is reduced to restore bone apposition and alignment and can be achieved by either closed or open methods. Closed reduction involves the manipulation of the fracture into a functional position with traction applied to the distal segment to separate the impacted fragments and force applied to provide realignment. When an open reduction is required, the fracture is surgically exposed, and bone fragments are manipulated directly. Open reduction is indicated when closed reduction methods fail, with most displaced fractures in weight-bearing bones, or with intra-articular fractures in which the joint surface must be perfectly restored to prevent the development of posttraumatic arthritis.

Maintenance of Reduction

Once the fracture has been reduced, alignment must be maintained until the process of bone healing is completed. Maintaining alignment requires some form of fracture immobilization, which may include casting, traction, functional bracing, and internal or external fixation. The type of immobilization employed depends on fracture stability or its propensity for displacement, with the traditional method of immobilization most commonly being a circumferential plaster or fiberglass cast. A cast protects and maintains fracture alignment until healing occurs. Early clinical and radiographic follow-up is necessary to ensure that fracture reduction is not lost as swelling diminishes.

Continuous traction applied through the skin, the skeleton, or by gravity is a technique that can both effect and maintain reduction. Skin traction is useful in small children or to temporarily splint an adult with a hip fracture before surgery. Skeletal traction requires that a pin be inserted through bone distal to the fracture site. Large **distraction** forces can then be applied directly to the bone and can overcome the contractile forces of large muscles in patients with pelvic, femoral, or tibial fractures (Figure 28-11). Gravity acting through a dependent extremity can also act as a traction force. In humeral fractures, the weight of the distal arm applies traction if the body is kept upright (Figure 28-12A). Application of a forearm cast can augment this type of traction (Figure 28-12B). This technique is rarely used and largely replaced by functional bracing.

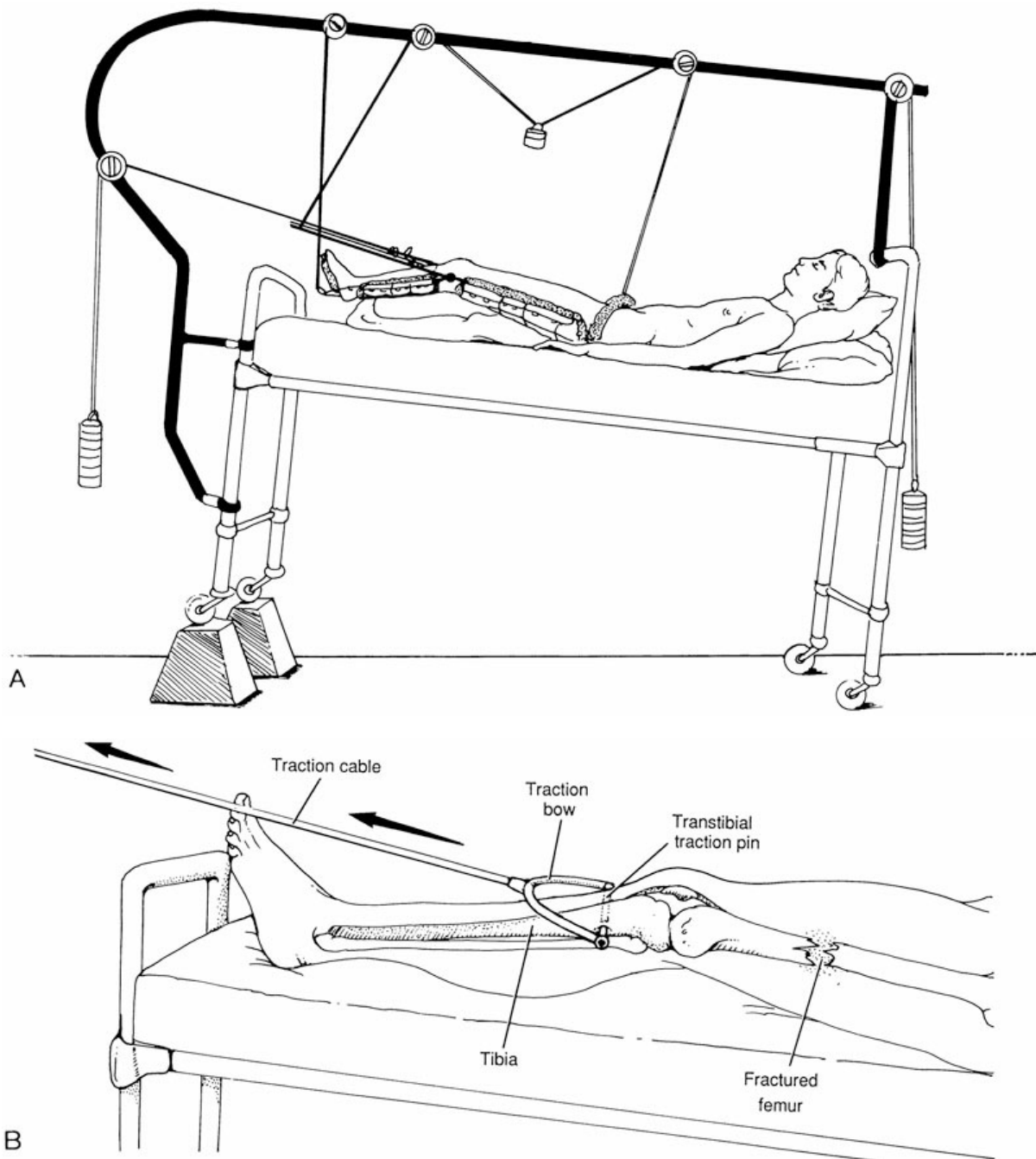

Figure 28-11 A, Skeletal traction applied through a pin placed in the tibia is useful for treating femur or pelvic fractures. B, The leg is supported in a suspension apparatus, and the foot of the bed is raised to permit body weight and gravity to act as countertraction. (From Lawrence PF. *Essentials of Surgical Specialties*. 3rd ed. Philadelphia, PA: Lippincott Williams & Wilkins; 2007.)

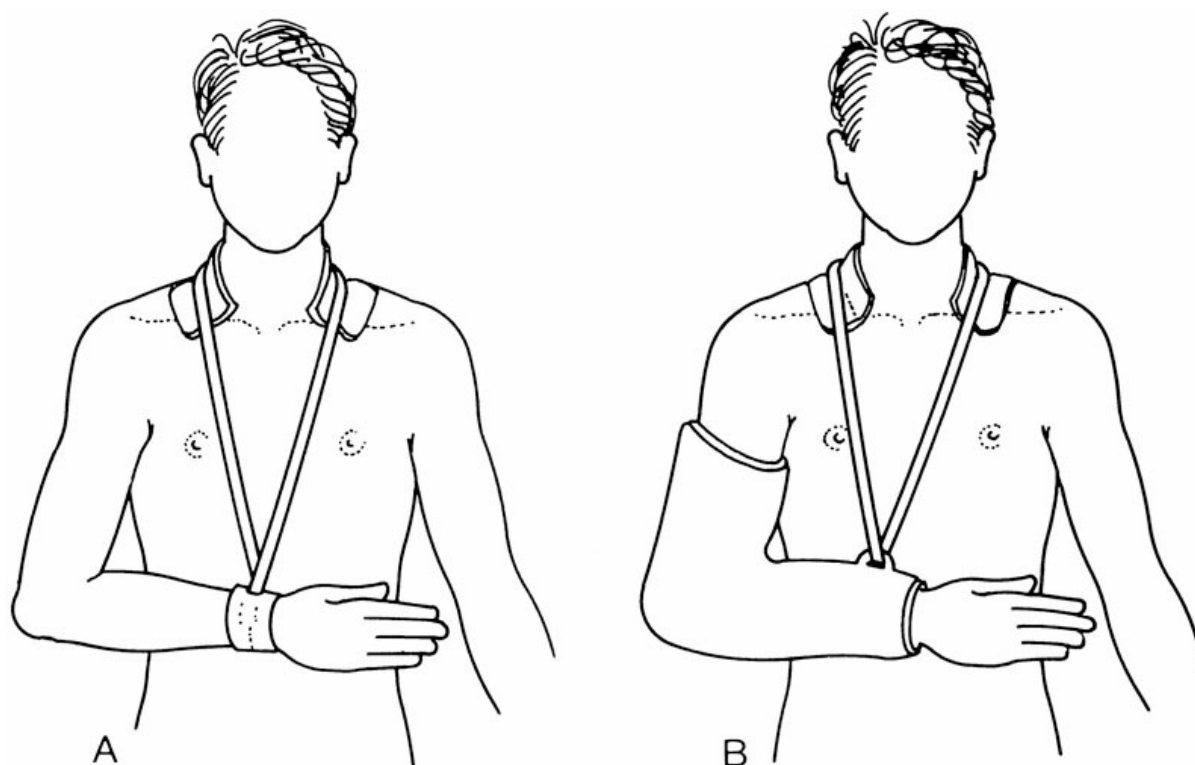

Figure 28-12 Gravity traction. A, With the weight of the arm supported by a collar and cuff. B, With a hanging cast. (From Lawrence PF. *Essentials of Surgical Specialties*. 3rd ed. Philadelphia, PA: Lippincott Williams & Wilkins; 2007.)

Several complications are associated with casts and traction. Circumferential bandages may cause circulatory impairment in acutely traumatized limbs in which further swelling is expected. To prevent this complication, a splint is generally used in the acute treatment of fractures, which is then replaced by a circumferential cast after initial swelling subsides. A cast or dressing that is too tight must be completely released to the level of skin. Excessive traction can cause nonunion and peripheral nerve injury. Ulcerative skin problems may occur with both skin and skeletal traction. Skeletal traction causes frictional shearing forces between the patient's sacrum and the bed, which can result in a sacral decubitus ulcer. A poorly applied cast can cause a pressure ulcer over an inadequately padded bony prominence or a displaced bone end. Joint stiffness and muscle atrophy are common problems after prolonged immobilization.

Functional braces that are used most often for humeral shaft fractures allow for early joint motion while maintaining fracture alignment through a compressive hydraulic effect on the soft tissues. Conversion from a cast or splint to a functional brace after early evidence of fracture healing hastens both healing and rehabilitation.

Internal fixation devices include pins, screws, plates (Figure 28-13), circumferential wires or bands, and intramedullary rods (see Figure 28-19). Indications for internal fixation are listed in Table 28-2. Metallic fracture fixation implants may appear sturdy on radiographs. However, like a cast, they simply position the fracture until healing is complete. Fracture fixation hardware should be considered an internal splint that must respect the biology of fracture healing. The mere presence of an internal fixation device does not guarantee fracture healing. If the fracture does not unite, repetitive (cyclic) loading of a fracture implant will ultimately

lead to its loosening or to breakage. Whenever internal fixation is employed, there is a race between fracture healing and implant failure. Although internal fixation enhances early patient mobility, it has a number of potential complications. Internal fixation requires a surgical exposure that itself can devitalize tissue and adds to the risk of infection and nonunion. A second surgical procedure may be needed if the implant is to be removed. Finally, after hardware removal, the bone can refracture through screw holes, especially when they are in cortical, diaphyseal bone.

TABLE 28-2 Indications for Internal Fixation of a Fracture

Failure of nonoperative reduction methods
Anatomic reduction of intra-articular fractures
Fractures not amenable to traction or cast immobilization (e.g., femoral neck fractures, intertrochanteric fractures in the elderly)
Pathologic fractures
Multiple fractures in the same extremity or same patient
Fractures in paraplegics (to assist nursing care)



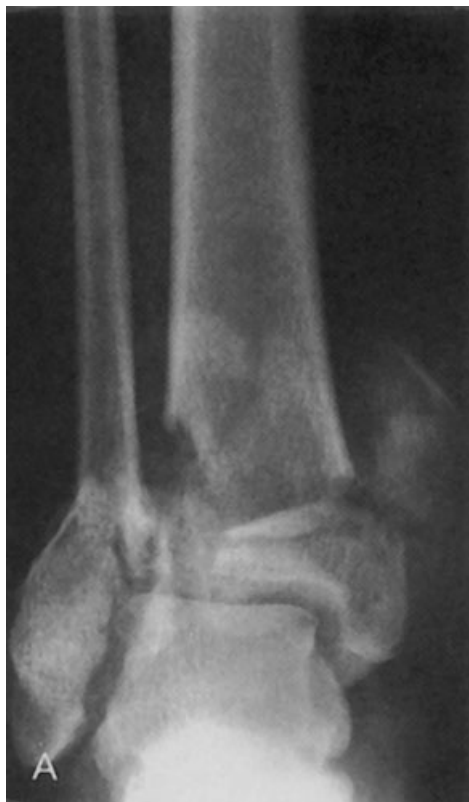

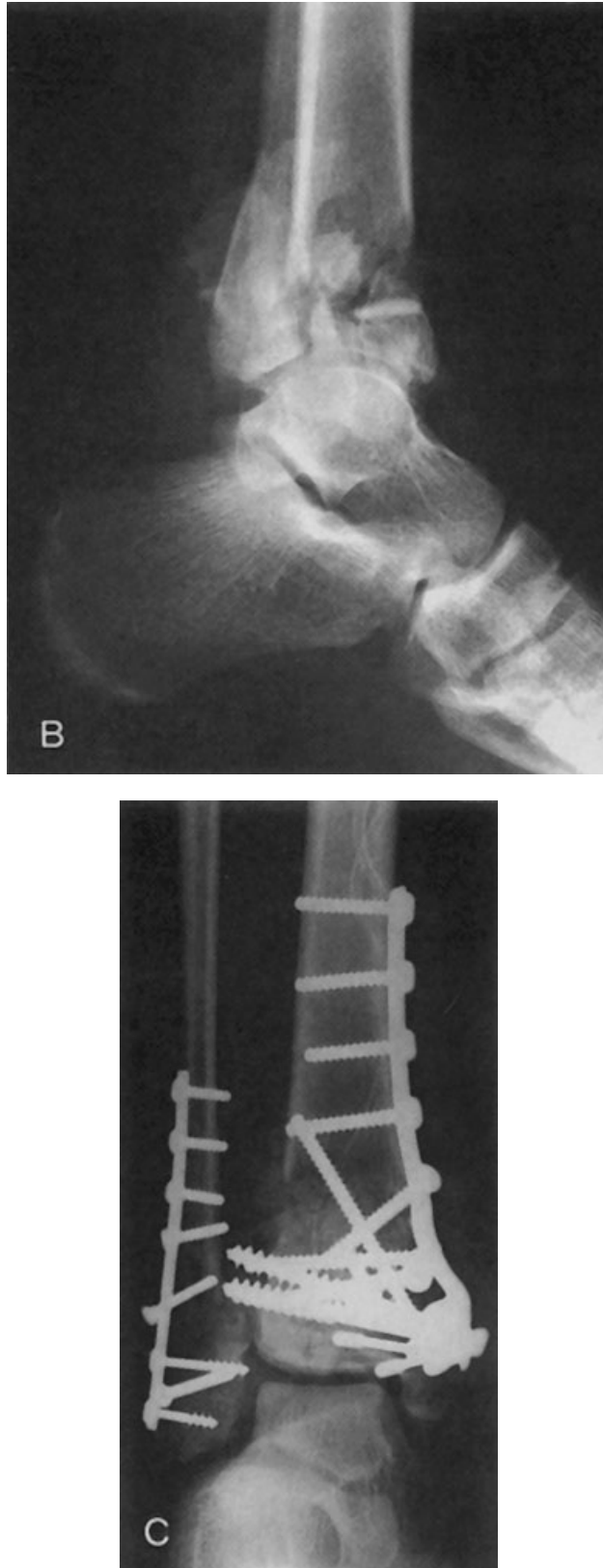

Figure 28-13 Radiographs of a comminuted ankle fracture. **A**, Anterior–posterior radiograph. **B**, Lateral radiograph. **C**, Intra-articular fracture treated with a complex array of internal fixation plates and screws. (From Lawrence PF. *Essentials of Surgical Specialties*. 3rd ed. Philadelphia, PA: Lippincott Williams & Wilkins; 2007.)

External fixation is a minimally invasive method of maintaining fracture alignment. Threaded pins are placed into the bone above and below the fracture site and are attached to an external frame to immobilize the fracture (Figure 28-14). Indications for external fixation are listed in Table 28-3. Complications include pin track infection and delayed union.

TABLE 28-3 Indications for External Fixation of a Fracture

Open, unstable fractures (to allow access to and care of the wound and to avoid the use of internal fixation devices in contaminated wounds)
Infected fractures
Unstable pelvic fractures
Severely comminuted or unstable fractures not amenable to internal fixation
Fractures involving bone loss in which bone length must be maintained until a bone graft can be performed

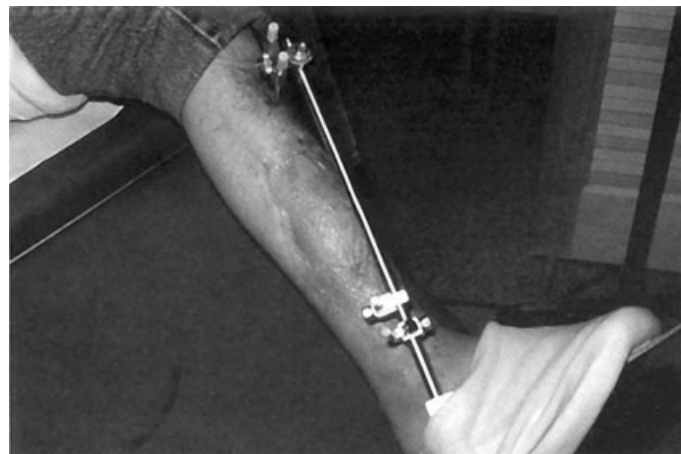

Figure 28-14 Severely comminuted open tibia fracture treated with an external fixator. This form of fixation immobilizes the fracture yet permits access to the wound for observation and care. (From Lawrence PF. *Essentials of Surgical Specialties*. 3rd ed. Philadelphia, PA: Lippincott Williams & Wilkins; 2007.)

Rehabilitation of Function

Rehabilitation planning begins with the initial phases of fracture management. To avoid joint stiffness common to periarticular and intra-articular fractures, the limb is immobilized in a position of maximum function. Isometric exercises of immobilized muscles are started to avoid excessive atrophy. Range-of-motion exercises for adjacent joints that are not immobilized are encouraged from the onset of care. After a cast or brace is removed, active range-of-motion and resistive muscle strengthening exercises are initiated.

The speed of rehabilitation depends on the rate and quality of fracture healing. Exuberant rehabilitative activities or exercises may result in delayed healing, implant failure, and loss of reduction. A rational rehabilitation plan incorporates those factors that influence the speed and success of fracture healing. These factors include the amount of energy imparted to the bone during injury (open, multifragmented, and displaced fractures heal slowly), the type of bone involved (cancellous or cortical), the integrity of the soft tissue envelope, and the patient's general health or nutritional status and age (children heal more rapidly than

adults).

Bone healing is evaluated clinically and radiologically. Clinically, healing is evident when the fracture is no longer tender to palpation or mobile when stressed. Radiographically, healing is evident when distinct bony trabeculae are seen crossing the fracture site on radiographic images.

Complications of Fracture Healing

Local Complications

Local complications of fracture healing include infection, delayed union, nonunion, malunion, avascular necrosis, and, in children, growth disturbances. Fractures that are open, either from injury or surgical intervention, have a higher incidence of infection than closed fractures. Delayed union is characterized by fracture healing that appears to be taking longer than usual. Nonunion is characterized by incomplete fracture healing. The nonunited fracture gap may be filled with fibrous tissue or, if subjected to significant motion, may form a synovial membrane with joint fluid called a pseudarthrosis (a “false joint”). Delayed unions and nonunions are caused by fracture separation, soft tissue interposition, excessive fracture motion, inadequate vascularization of the fracture segments, or infection. When a fracture heals with a deformity that causes cosmetic or functional impairment, it is called a malunion. Malunited fractures can be shortened, angulated, or rotated. A corrective osteotomy may be required to regain alignment and function.

Avascular necrosis occurs when the blood supply to a bone is injured by the traumatic event (see section on Bone Necrosis later in this chapter). Bones that are extensively covered by articular cartilage and have a minimal muscular envelope are particularly vulnerable to osteonecrosis (e.g., the femoral head, the scaphoid, or the talus).

Growth disturbance is a fracture complication specific to children. The epiphyseal plate is composed of cartilage and is the site of longitudinal growth in bones. Because cartilage is weaker than bone, the growth plate is often involved in pediatric fractures. Fractures in children may damage the growth plate, especially by compressive or shearing mechanisms. When the entire growth plate is damaged, growth will cease, and the affected limb will be shorter than the unaffected limb by the end of growth. If only part of the epiphyseal plate is damaged, the bone may grow asymmetrically and cause an angular deformity. A growth plate injury can be detected only by serial radiographs. Most growth plate problems can be identified by radiographs taken at the 1-year anniversary of the injury, a date that parents should mark down so they are reminded to present for follow-up radiographs. Lower limb shortening of less than 1 cm is well tolerated; shortening between 1 and 2 cm can be managed by a shoe lift. A leg length discrepancy of more than 2 cm can be corrected by fusion of the opposite growth plate, a procedure known as epiphysiodesis. The timing of this procedure is calculated from growth tables. Angular deformity from a partial growth plate arrest is managed surgically and is best handled when diagnosed early.

Posttraumatic arthritis is a complication of displaced intra-articular fractures. Articular cartilage has no blood supply and depends on synovial fluid for nourishment. When injured, articular cartilage has minimal healing potential. If intra-articular fractures are not anatomically reduced, the irregular surface may cause rapid arthritic change.

Arthritis can also develop indirectly from a severe angular deformity. Weight-bearing forces can be concentrated in the part of the joint causing abnormal stress concentration and joint wear. Depending on the

magnitude of injury, posttraumatic arthritis can occur rapidly or slowly over a decade or more. Patients who have had a traumatic hip dislocation, for example, usually have hip arthritis in 10 to 20 years later.

Systemic Complications

Systemic complications are unusual following a fracture and usually result from trauma in general and not from the fracture itself. These complications include shock, sepsis, tetanus (in open injuries), gas gangrene, venous thrombosis, and fat embolism. The emergent stabilization of spine, pelvic, and long bone fractures is necessary to minimize blood loss and to allow a patient to sit upright and receive proper pulmonary physiotherapy. Accomplishing this can significantly decrease the incidence of respiratory insufficiency in multisystem trauma patients.

Joint Subluxation and Dislocation

Diagnosis and Evaluation

Subluxation of a joint is usually a transient phenomenon, when articular surfaces of a joint become partially separated. When a joint is dislocated, the articular surfaces of a joint are no longer in contact with each other, and the patient is reluctant to move it. The limb may be held in a typical posture (e.g., when a hip is posteriorly dislocated, the thigh is held in flexion, adduction, and internal rotation). Neurovascular structures, in close proximity to joints, can be injured with dislocations, especially in older patients whose arteries may be thickened by atherosclerotic plaque. Not all vascular injuries are acute occlusive phenomena. An intimal tear of the artery may slowly cause thrombus formation, delaying the presentation of vascular compromise. Therefore, serial neurovascular evaluations are essential after the reduction of a dislocated joint. Asymmetry in pulses, which is detected by palpation, Doppler ultrasonography, or ankle-brachial index (ABI) determination, warrants further vascular workup, especially in young patients who have had little stimulus to develop collateral circulation.

Radiographs of the involved joint are obtained in the dislocated posture. This radiograph demonstrates the pathology and allows the treating physician to infer which specific ligamentous structures are damaged. Like a fracture, a dislocation can be described as open or closed and according to the position of the distal fragment relative to the proximal fragment. If radiographic assessment will be delayed and if skin is compromised (e.g., ankle fracture or dislocation) or if neurovascular integrity is in question (e.g., knee dislocations), then reduction should be attempted immediately.

Treatment

Dislocations are usually realigned by traction along the normal axis of the extremity. Occasionally, bone or soft tissue may be interposed between joint surfaces and will require a surgical (open) reduction. Postreduction radiographs must be taken to ensure the adequacy of reduction and rule out an associated fracture.

Common Musculoskeletal Injuries

Upper Extremity

Carpal Scaphoid Fracture

The scaphoid is the bone most frequently fractured of the carpal bones. A fracture through the waist of the

scaphoid usually occurs after a fall on the outstretched hand, with the wrist positioned in dorsiflexion and radial deviation. If a fracture is suspected from the mechanism of injury and tenderness in the anatomic snuff box, the patient should be treated as if there were a fracture (even if radiographic views do not indicate a fracture). A bone scan, CT scan, or follow-up radiographs at 7 to 14 days will confirm or disprove the diagnosis. The scaphoid bone is extensively covered by hyaline cartilage and has limited soft tissue attachments and blood supply. Complications of avascular necrosis, delayed union, and nonunion are increased by failure to treat a scaphoid fracture initially. Undisplaced fractures are treated in a thumb spica cast (a forearm cast extended to incorporate the thumb in the pinch position). Displaced scaphoid fractures are treated by open reduction and internal fixation.

Distal Radius Fracture

A distal radius fracture is also caused by falling on an outstretched hand. When this injury causes a transverse fracture of the distal radius just proximal to the wrist, it is referred to as a Colles fracture. It is a common fracture in elderly, osteoporotic patients. Radiographically, dorsal comminution can be noted, and the distal fragment is impacted and shortened with apex palmar angulation (Figure 28-15), and the ulnar styloid is often fractured as well.



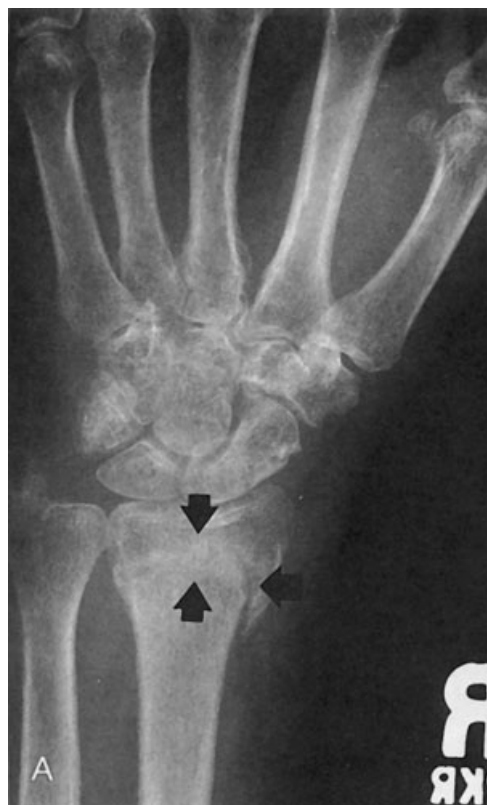

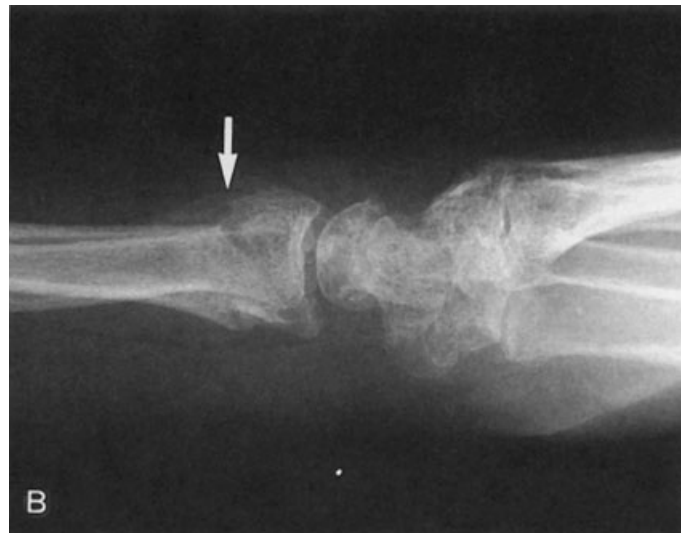

Figure 28-15 Colles fracture of the distal radius is common to osteoporotic patients. The fracture occurs from a fall on an outstretched dorsiflexed hand. **A**, The anterior–posterior view demonstrates the impaction and shortening of the distal fragment (*arrows*). **B**, The lateral radiograph shows the dorsal cortex of the radius to be comminuted and impacted, which results in apex palmar angulation. (From Lawrence PF. *Essentials of Surgical Specialties*. 3rd ed. Philadelphia, PA: Lippincott Williams & Wilkins; 2007.)

Reduction is obtained by longitudinal traction applied to the hand, disimpacting the fracture. The wrist and distal fragment are manipulated into flexion and ulnar deviation to correct the dorsal and radial displacement. After reduction, a splint is applied from the elbow to the palm. A repeat radiograph should be taken following reduction at approximately 10 days to assess whether the reduction has been maintained. If it has not, a repeat manipulation or external fixation is required. The deformity tends to recur because of dorsal cortical comminution. Occasionally, Kirschner wires, or K-wires, are inserted percutaneously to prevent loss of fracture alignment.

The median nerve is in proximity to the volar aspect of the wrist. Its function must be documented before and after fracture manipulation. The shoulder–hand syndrome is a common complication of a Colles fracture in the elderly. In this syndrome, shoulder and finger stiffness results from disuse during the treatment period. Patients are encouraged to exercise the shoulder and fingers during the early phases of fracture healing.

Olecranon Fracture

An olecranon fracture is usually caused by a fall in which there is a direct blow to the point of the elbow. The fracture is displaced by contraction of the triceps muscle. Thus, there is loss of active elbow extension. The fracture also involves the elbow joint surface, and any displacement of the fracture fragments requires an open reduction to restore the articular surface and triceps integrity.

Pulled Elbow

This is a painful condition that affects young children aged 1 to 4 years. It occurs frequently when the child has been pulled forcibly by the hand. The child tends to hold the elbow slightly flexed and avoids moving it. The pain is believed to be due to impingement of the annular ligament of the radial neck. Treatment is to flex the elbow slightly and supinate the child's hand, which repositions the annular ligament around the radial

neck and relieves the symptoms.

Supracondylar Humerus Fracture

A supracondylar humerus fracture is commonly seen in children 5 to 10 years of age. It occurs from a fall on an outstretched hand with the elbow extended. The distal fragment is usually displaced posteriorly. It can cause significant neurovascular complications by entrapping the brachial artery and the median and radial nerves, either at the time of injury or during reduction (Figure 28-16). This fracture is a frequent cause of a forearm **compartment syndrome** because of ischemia (Volkmann's ischemic contracture). It must be treated with great care and vigilance. Usual management of displaced fractures is with prompt reduction and percutaneous pin fixation in the operating room.

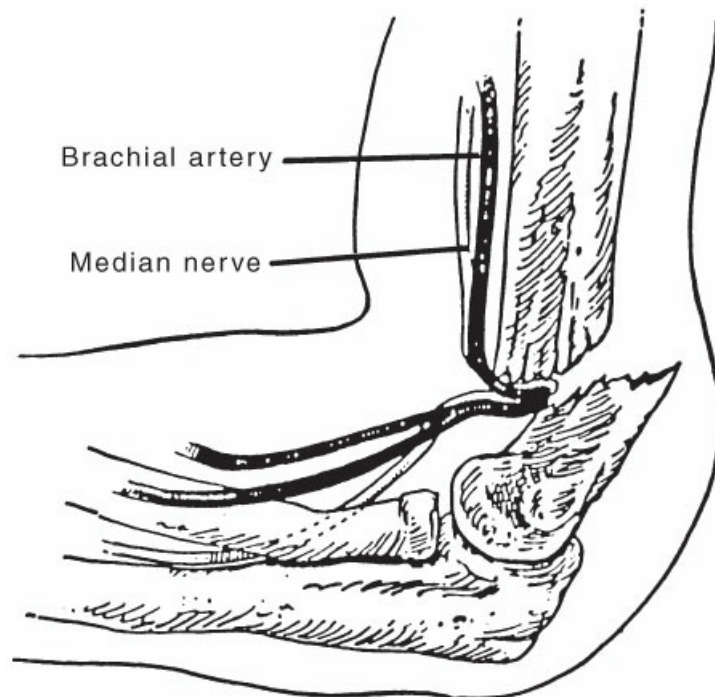

Figure 28-16 The dangerous supracondylar distal humerus fracture may entrap the brachial artery and the median and radial nerves. This fracture is associated with forearm compartment syndrome and warrants cautious and frequent neurovascular monitoring. (Reprinted with permission from American Academy of Orthopaedic Surgeons. Athletic Training and Sports Medicine. 2nd ed. Park Ridge, IL: American Academy of Orthopaedic Surgeons; 1991:277.)

A forearm compartment syndrome can be caused by kinking of the brachial artery at the site of the supracondylar fracture. If the flow of blood with the delivery of oxygen and removal of metabolic waste from the muscles is not restored, severe and even permanent muscle injury can occur. If muscle is ischemic at normal body temperature for more than 2 hours, there is some permanent muscle damage. If the warm ischemia time exceeds 8 hours, then the muscle is likely dead, and revascularizing the limb can lead to systemic complications from hyperkalemia and release of myoglobin. The flexor compartment of the forearm is completely dependent on the blood supply from the brachial artery. If the muscles die, the fibers contract and leave a nonfunctional hand because of fingers and thumb being flexed into the palm. There is no effective

tendon transfer to restore hand and wrist function when the entire flexor compartment has stiffened and scarred.

Shoulder Dislocation

The shoulder is the most frequently dislocated joint in the body. In more than 90% of traumatic dislocations, the humeral head is anterior to the scapular glenoid fossa (Figure 28-17A), which can endanger the axillary nerve and artery. The integrity of the axillary nerve should be documented by testing sensation over the deltoid patch and motor function of the deltoid muscle before and after reduction of the shoulder dislocation. An anterior shoulder dislocation occurs with forced external rotation of the abducted arm. This type of injury may be caused by an arm tackle in football or by blocking a basketball shot.



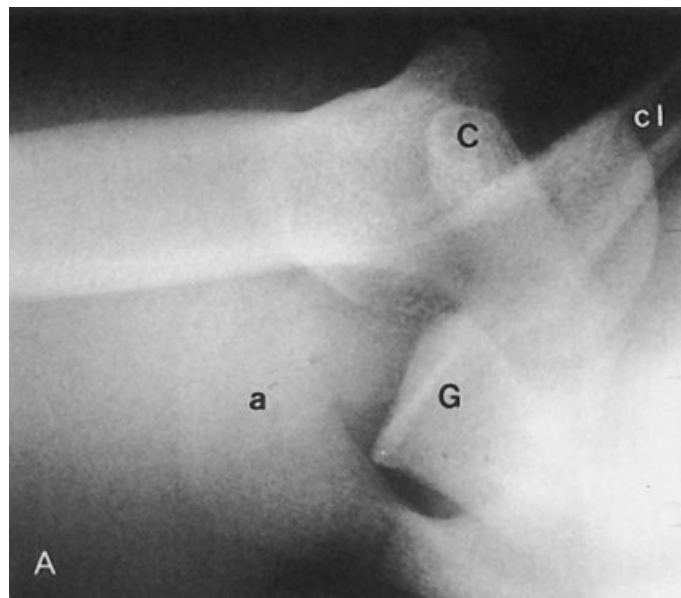

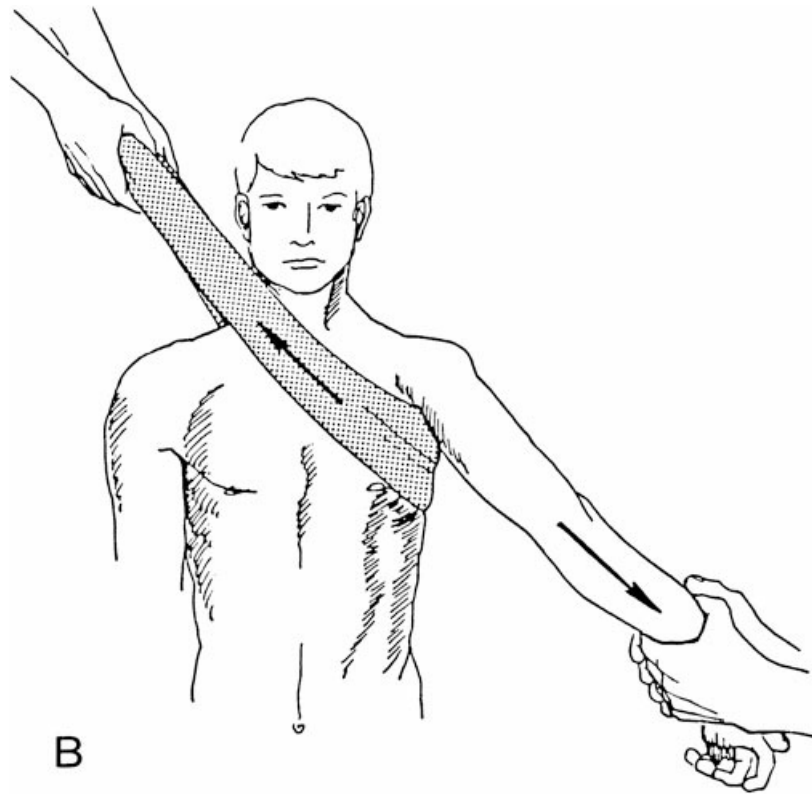

Figure 28-17 **A**, Axillary lateral radiograph of an anterior shoulder dislocation. The humeral head lies out of the glenoid fossa (*G*). The coracoid process (*C*) is an anterior scapular structure and orients the film. **B**, Closed reduction of an anterior shoulder dislocation via traction countertraction. *a*, acromion; *cl*, clavicle. (Reprinted with permission from Rockwood C, Green D. *Fractures in Adults*. 3rd ed. Philadelphia, PA: JB Lippincott; 1982:1092.)

Reduction can be achieved by gradual shoulder abduction while longitudinal traction is placed on the arm and countertraction is placed through the axilla with a sheet (Figure 28-17B). Sedation and muscle relaxation facilitate the manipulation.

Posterior shoulder dislocations, although rare, are often missed because of improper interpretation of the AP radiograph, which appears to show the humeral head aligned with the glenoid. An axillary view shows the humeral head to lie posterior to the glenoid, which should reinforce the principle that two radiographs taken in perpendicular planes are needed for proper radiographic evaluation of any bony structure. Clinically, the arm is held internally rotated and cannot be externally rotated beyond the neutral position. A posterior dislocation should be considered in all patients with shoulder symptoms after an electrocution or a seizure caused by epilepsy, alcohol withdrawal, electroconvulsive therapy, or electrocution.

Lower Extremity

Hip Fractures

Low-energy hip fractures are common in elderly, osteoporotic patients. They account for about 33% of admissions to large orthopedic centers. The common types are femoral neck (see Figure 28-5A) and intertrochanteric hip fractures (Figure 28-18). In both fractures, the affected limb is externally rotated and

shortened. The patient cannot bear weight, and slight amounts of hip motion cause pain.

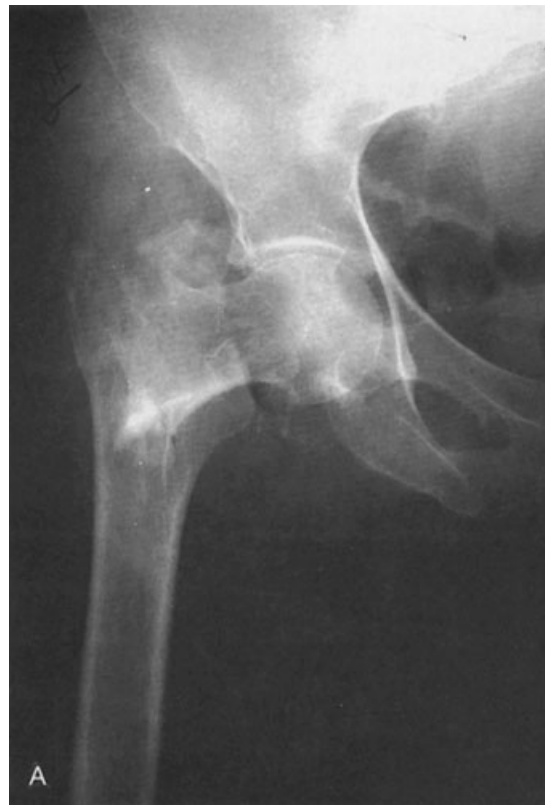

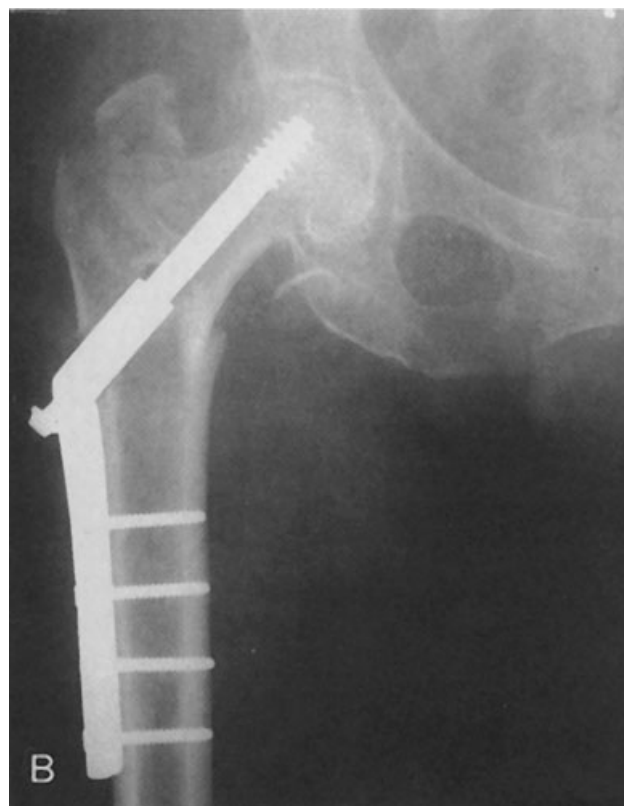

Figure 28-18 **A**, Intertrochanteric hip fracture. The bone is osteopenic and rarefied. **B**, This fracture has been reduced and internally fixed with a screw and sideplate device. This type of fixation will permit early patient

mobilization. (From Lawrence PF. *Essentials of Surgical Specialties*. 3rd ed. Philadelphia, PA: Lippincott Williams & Wilkins; 2007.)

The blood supply to the femoral head comes from vessels that run along the posterior femoral neck. These vessels can be damaged by a femoral neck fracture. If the femoral head is rendered avascular, the bone cells die. When dead bone is subjected to repetitive weight-bearing loads, it will collapse and fragment. Femoral neck fractures have a higher incidence of nonunion because the fracture is within the hip joint (intracapsular), with a thin periosteum and no muscle envelope. Femoral neck fractures are either reduced and surgically fixed or, because of attendant complications, replaced with a metal hemiarthroplasty. An intertrochanteric hip fracture occurs outside the hip joint (extracapsular). There is a good blood supply, and the fracture usually heals (Figure 28-18A). Intertrochanteric fractures are reduced under radiographic guidance and fixed with a sliding screw and sideplate device (Figure 28-18B). Surgical treatment allows for early patient mobilization and decreases problems related to prolonged bed confinement (e.g., pneumonia, thrombophlebitis, decubitus ulcers).

Femoral Shaft Fractures

The femoral shaft is the strongest bone in the body. In young patients, femur fractures require high-energy trauma and are incurred by motor vehicle accidents and falls from heights. Blood loss may be considerable. In a closed fracture, 1 to 3 units of blood may be lost into the thigh, and the patient may present in hypovolemic shock. Other sources of hypovolemia (such as intra-abdominal and intrathoracic injuries or pelvic fractures) must be excluded. In all patients with a fractured femur, the pelvis and hip must be assessed radiologically to rule out associated fractures or dislocations. Knee stability should be evaluated.

Closed, interlocked intramedullary nailing is the preferred treatment (Figure 28-19). Because the nail can be locked proximally and distally, the fracture can be rendered quite stable and allow early ambulation. This approach prevents the lengthy periods of bed rest required with skeletal traction (see Figure 28-11) and minimizes the risks of venous thrombosis, knee stiffness, quadriceps contracture, muscle atrophy, and disuse osteoporosis.



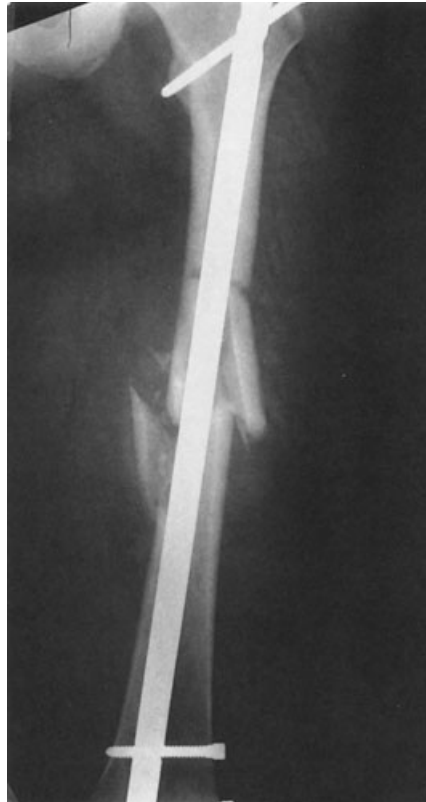

Figure 28-19 Comminuted femoral shaft fracture after internal fixation with an interlocked intramedullary nail. (From Lawrence PF. *Essentials of Surgical Specialties*. 3rd ed. Philadelphia, PA: Lippincott Williams & Wilkins; 2007.)

Hip Dislocation

Hip dislocation often occurs in motor vehicle accidents when the knee strikes the dashboard. Seated posture places the hip in adduction and 90° of flexion. The longitudinal load of unrestrained dashboard impact drives the hip posteriorly out of the acetabular socket and may stretch the sciatic nerve. All patients with posterior hip dislocations should be assessed for a foot drop. The hip should be reduced urgently and associated fractures repaired to restore stability of the hip joint. Delays in treatment beyond 8 to 12 hours from injury can increase the risks for avascular necrosis of the femoral head and posttraumatic arthritis of the hip.

Tibia and Fibular Shaft Fracture

Shaft fractures of the tibia and fibula occur nine times more often than femoral shaft fractures. Almost 33% of the tibial surface is subcutaneous. For this reason, tibia fractures are often open and contaminated. The limited blood supply to the tibia causes fractures of this bone to have delayed union and nonunion. Tibia fractures are at risk for compartment syndrome (discussed later), which requires attentive observation and early diagnosis. The key clinical sign in a conscious patient is pain that is out of proportion to the injury. Complications associated with tibia fracture management are the most frequent cause of trauma-related orthopedic malpractice suits.

Closed reduction and above-the-knee cast immobilization are the standard treatment for uncomplicated closed fractures of the tibia and fibula. Open reduction and internal fixation are considered only when an acceptable reduction cannot be achieved by closed means or the reduction cannot be maintained by a plaster

cast. External fixation (see Figure 28-14) is frequently used in managing open fractures of the tibia: stability and alignment of the fracture fragments are maintained while allowing access to treat the soft tissue wound. Current trends are toward adequate surgical debridement at the time of injury followed by internal fixation. The implant of choice is a reamed intramedullary nail.

Ankle Injuries

Ankle injuries are common in young, athletic individuals and may involve both ligamentous and bony structures. The ankle is a mortise and tenon joint. The three-sided mortise is composed of the tibial malleolus, the tibial plafond (ceiling), and the fibular malleolus. The talus represents the tenon. The mechanism of injury can be inferred from the plane of the fracture line (Figure 28-20). A transverse fracture line occurs from a tensile or “pulling off” force. Thus, when the medial malleolus fracture is transverse, it suggests an abduction (eversion or pronation) force of the foot on the leg (Figure 28-20B and C). If the lateral malleolus fracture is transverse, the force applied to the foot is adduction (inversion or supination; Figure 28-20A). A spiral fracture configuration implies a rotatory force. A coronal plane spiral fracture is a common lateral malleolar fracture pattern and is seen when the foot is externally rotated on the leg and body (Figure 28-20C). Bimalleolar ankle fractures are common. When a posterior tibial fragment is seen on the lateral radiograph, it is called a trimalleolar fracture, and it results from vertical loading of the plantar flexed ankle (Figure 28-20D).

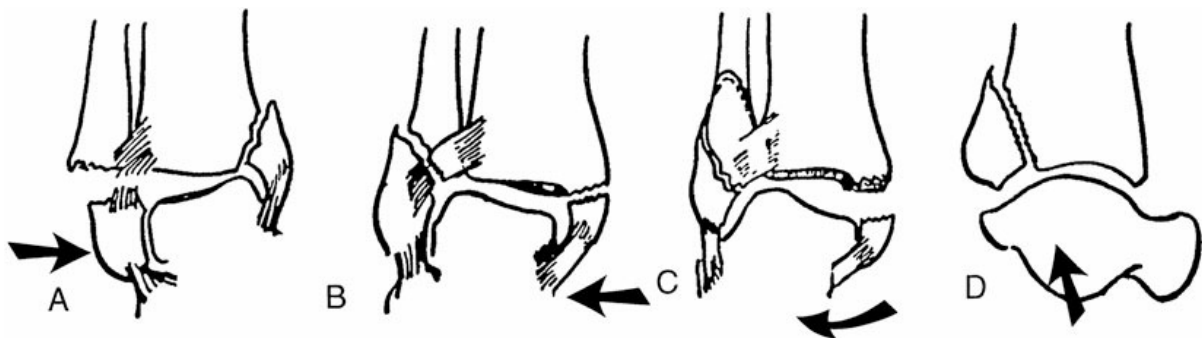

Figure 28-20 Ankle fractures. The basic mechanism of injury can be identified by the characteristic fracture patterns. A transverse fracture line implies that tensile, avulsive force was applied to the bone and is usually the first fracture to occur in the injury pattern. **A**, Adduction (inversion), in which the lateral malleolus is pulled off transversely and the medial malleolus is pushed off obliquely by the talus. **B**, Pure abduction (eversion) in which the medial malleolus is pulled off transversely, the fibula pushed off obliquely by the talus. The lateral malleolus is fractured in the sagittal plane. In some cases, the fibula is fractured above the joint line, indicating a tear in the interosseous membrane. **C**, Abduction (eversion) and external rotation (common), in which the medial malleolus is pulled off transversely, whereas the lateral malleolus is obliquely fractured by the talus as it externally rotates and abuts the fibula. The fibular fracture is in the coronal plane. **D**, Vertical load, in which the posterior malleolus, seen best on a lateral x-ray film, can be fractured by a vertical compression load as the talus impacts the posterior tibia. The addition of this fracture fragment to any of the above constitutes a trimalleolar fracture. (Reprinted with permission from Rockwood C, Green D. *Fractures in Adults*. 3rd ed. Philadelphia, PA: JB Lippincott; 1982.)

Because ankle fractures are intra-articular, anatomic restoration of the joint congruity is an essential

treatment principle. One millimeter of ankle displacement can reduce joint surface contact by 40%. Anatomic open reduction with internal fixation is the ideal treatment for displaced ankle fractures.

Spinal and Pelvic Fractures

Spinal and pelvic fractures in young people result from high-velocity trauma and are associated with intrathoracic, intra-abdominal, and extremity injuries. In the elderly, spine fractures may occur after minimal trauma in bone that is weakened by osteoporosis or tumor.

Spinal Fractures

Spinal stability is the critical concept in the treatment of spinal fractures. The spine is unstable if unprotected movement causes fracture displacement that can compromise the integrity of neural structures. In all cases of suspected spinal injury, a complete and detailed baseline neurologic assessment should be performed and documented as soon as the patient's condition permits. In unconscious patients or in those with any injuries above the level of the clavicle (facial), the cervical spine is presumed to be injured until proven otherwise (see Chapter 9). Patients with minor wedge compression fractures (see Figure 29-5B) of the lower thoracic or lumbar spine often develop an ileus from retroperitoneal bleeding and should not be fed enterally until the ileus has resolved. If paraplegia results from a catastrophic spinal column injury, the signs of other injuries are masked by the lack of sensation. A systematic and thorough examination of all vital structures must therefore be carried out in patients with paraplegia. The patient with suspected spine trauma is properly splinted at the site of injury in a cervical collar with the head secured by taped sandbags. The thorax, abdomen, and extremities are strapped to a spine board. Consultation with a neurosurgeon or an orthopedic surgeon is indicated if the physician has any doubt about the stability of the spine injury.

Pelvic Fractures

The pelvis transfers body weight through the sacroiliac joints and acetabula in stance and through the ischial tuberosities in seated postures. The pelvis also protects the lower abdominal and genitourinary tracts. The pelvis houses the extensive vascular arborizations of the iliac vessels and the lumbosacral plexus of nerves. Pelvic fractures usually occur after high-velocity blunt trauma and can be associated with massive blood loss and multiorgan system injuries (Figure 28-21). Therefore, in a hemodynamically unstable patient, emergency pelvic stabilization with external fixation is considered essential to the trauma resuscitation. The two goals of acute pelvic fracture surgery are to stop bleeding and permit sitting stability to facilitate pulmonary physiotherapy.

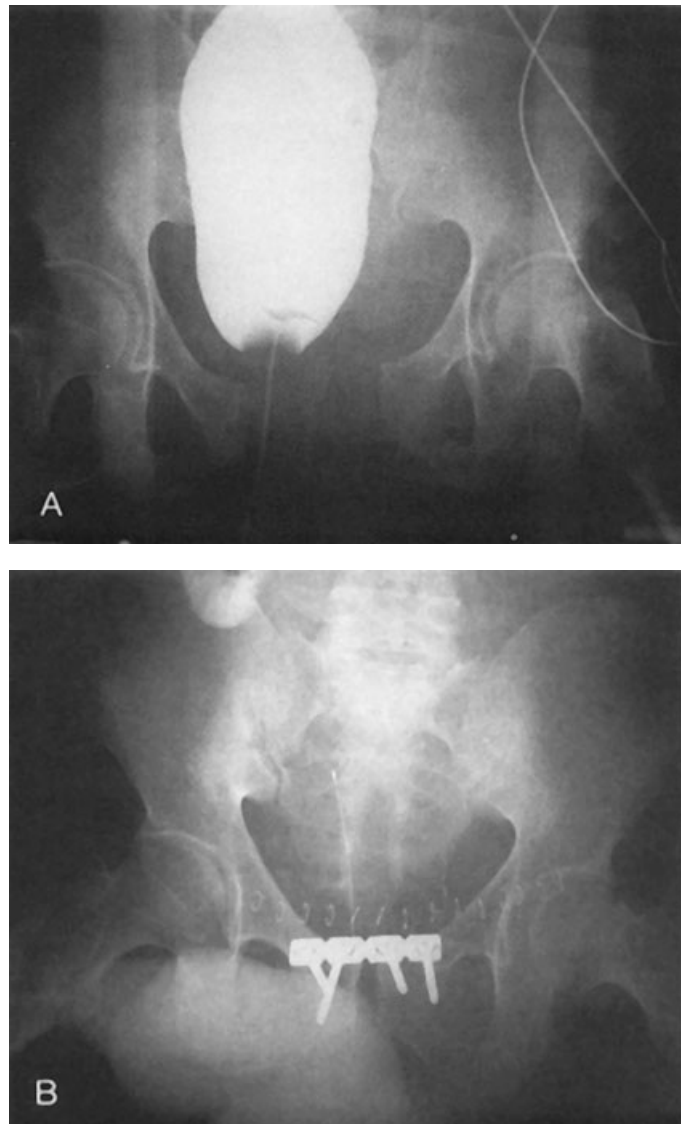

Figure 28-21 A, Anterior–posterior (AP) pelvis radiograph depicting diastasis of the symphysis pubis. The retrograde cystogram demonstrates bladder compression from a large pelvic hematoma. This type of pelvic injury can cause massive amounts of internal hemorrhage. B, AP pelvis radiograph after internal fixation with a plate and screws. Fracture reduction decreases pelvic volume, which both stabilizes and facilitates tamponade of bleeding fracture surfaces. (From Lawrence PF. *Essentials of Surgical Specialties*. 3rd ed. Philadelphia, PA: Lippincott Williams & Wilkins; 2007.)

Almost one in five pelvic fractures has a concomitant bladder or urethral injury in males. When blood is seen at the external urethral meatus or when the patient cannot pass urine, a retrograde urethrogram is obtained to evaluate the integrity of the urethra before an indwelling catheter is placed. With hematuria, an intravenous pyelogram is performed to show renal function. If blood is detected in the rectum or vagina, the pelvic fracture may be open. Open pelvic fractures are treated with a diverting colostomy after debridement and external fixation to prevent ongoing fecal soilage of the fracture.

TRAUMATIC AMPUTATIONS AND REPLANTATION

With the advent of microsurgical techniques, completely severed digits and limbs can be surgically reattached. Limb replantation is most successful if the part is amputated cleanly with a minimum of crushed tissue. Children enjoy better nerve regeneration than adults and are ideal candidates for replantation. A general rule applies to replantation: Because muscle tissue is sensitive to ischemic injury, the greater the amount of muscle attached to the amputated part, the poorer is the prognosis for its function after replantation.

The best amputation levels for replantation in adults are the thumb, multiple digits, and the wrist or metacarpal level of the hand. In children, amputations at any level have a good chance of successful replantation. Contraindications to replantation include amputations with large crush or avulsive components; body parts that have been amputated at multiple levels; individual digit amputations (other than the thumb), especially proximal to the middle phalanx; and amputation in older patients who have concurrent disease or mental instability.

An amputated part may remain viable for approximately 6 hours of warm (36°C) ischemia. Cooling decreases tissue metabolism and increases the duration of viability. Amputated tissues can tolerate up to 16 hours of cold (10°C) ischemia. Thus, preparation of a severed part for transportation should include cleansing of superficial contamination, wrapping in moist gauze, and placement in an air-tight plastic bag that is then immersed in ice water. Dry ice is never used because it causes frostbite and further tissue damage.

Of digital replants, 85% remain viable. Joint motion is usually about 50% of normal, and two-point sensory discrimination is protective (>10 mm) in half of adults yet almost normal (>5 mm) in children. All digits are cold intolerant for a period of at least 2 years, and 80% of epiphyses will continue to grow after replantation.

COMPARTMENT SYNDROME

Muscles are surrounded by a relatively stiff fascial membrane composed of fibrous collagen. These fibrous envelopes separate various muscles into anatomically distinct compartments (Figure 28-22). Bleeding and tissue swelling inside these membranes cause increased pressure within the fascial compartment. Under these circumstances, capillary blood flow to muscle and nerve is thus reduced, causing local acidosis, cell injury, and further edema. Compartment pressures can become so elevated that muscle and nerve necrosis result. Dead fibrotic muscle will cause joint contractures, and the limb function will be severely impaired.

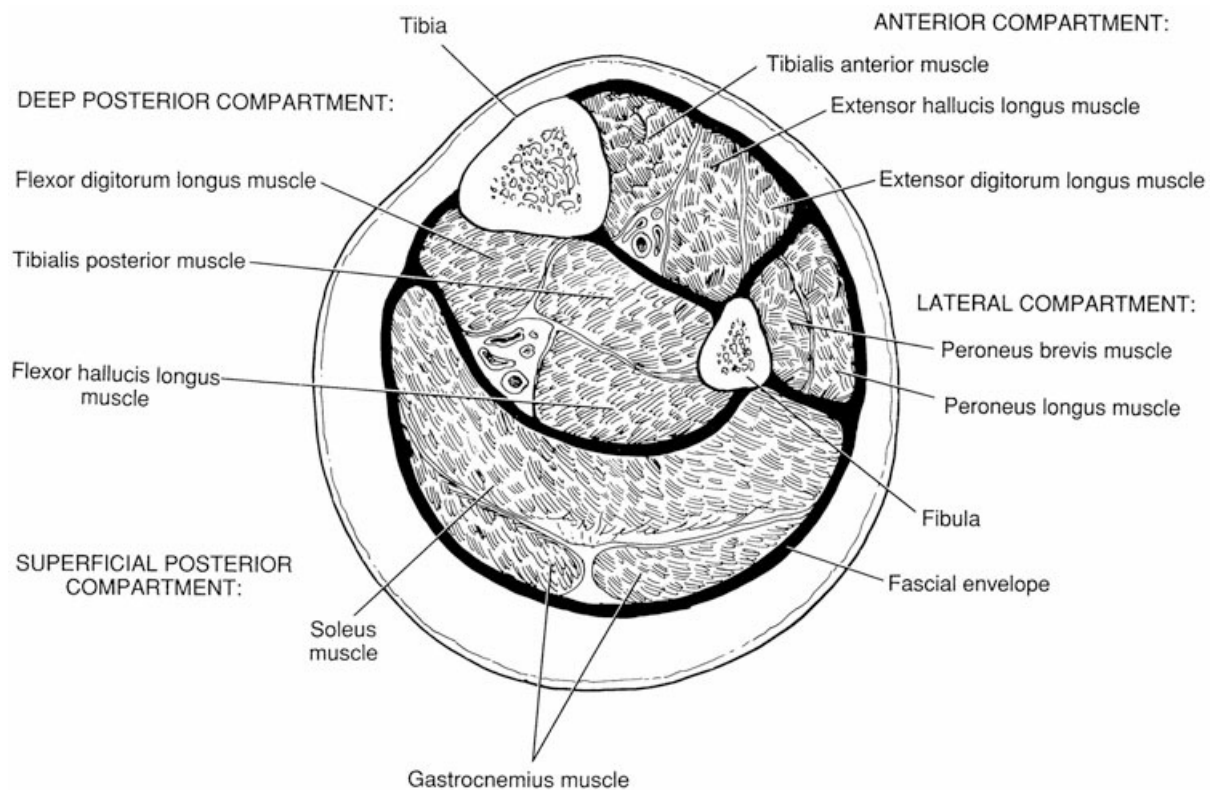

Figure 28-22 Four distinct leg compartments are separated by thick, unyielding fascial planes. (From Lawrence PF. *Essentials of Surgical Specialties*. 3rd ed. Philadelphia, PA: Lippincott Williams & Wilkins; 2007.)

A compartment syndrome can be caused by fractures, severe muscle contusions, crush injuries, and acute vascular occlusion followed by revascularization. They may be aggravated by casts. Fractures that cause the most compartment syndromes are supracondylar distal humerus (see Figure 28-16), both bones (radius and ulna) of the forearm, and proximal third tibia fractures.

The classic signs of a compartment syndrome caused by tissue ischemia are described by the four Ps: pain, paresthesia, paralysis, and pallor. Pain is the most useful clinical sign. It is intense and usually disproportionate to the injury. In addition, the pain is intensified on passive stretching of the muscles within the suspected compartment. If these symptoms and signs occur in the presence of one of the high-risk injuries, an urgent orthopedic consultation should be obtained regarding possible fasciotomy. It is important to remember that a compartment syndrome can occur in the presence of normal pulses and sensation. Systolic arterial pulse pressures are usually much higher than the 30 mm Hg interstitial compartment pressure at which myonecrosis begins.

A high index of suspicion and pain out of proportion to the injury should lead to the removal of all circular bandages or casts. The clinician should not wait for paresthesia, paralysis, or pallor. Decompression by open fasciotomy is indicated if compartment pressure is greater than 30 to 40 mm Hg in an unconscious or paralyzed patient. (Compartment syndrome is also discussed in Chapters 10 and 26.)

SPORTS-RELATED INJURIES

The recent emphasis on physical fitness has led to an increase in sports-related injuries. These injuries can be

classified as those caused by acute trauma or repetitive stress. All musculoskeletal tissues are composed of living cells that are stimulated by physical stress to become stronger. When these tissues are not stressed, bones, ligaments, muscles, and tendons will atrophy. The goal of exercise is to produce beneficial increases in physical strength and endurance through the controlled application of stress. Tissues gain strength following stress-induced microscopic breakdown by a process of hypertrophic repair. When the stresses of exercise overwhelm the normal reparative process, tissues become chronically injured and inflamed and ultimately fail. There is much to be learned about the proper duration, frequency, and intensity of physical training. For example, the “no pain, no gain” attitude toward exercise often exacerbates many injuries. Although pain may be an annoyance, it is also appropriate biofeedback signifying injury and the need for rest.

It has been calculated that, while running, the foot strikes the ground between 800 and 2,000 times per mile at a force of 2 to 4 times body weight. An average 140-lb man generates between 110 and 560 tons of ground reaction force per mile. This tremendous amount of force is dissipated by the shoe, the small joints of the foot, and the bones and muscles of the leg. Any of these tissues can and do fail with injudicious exercise.

This section describes the more common injuries related to acute trauma and chronic, repetitive overuse. Many of these syndromes can occur as occupational injuries in which a given task is repeated with great frequency and without adequate periods of restorative rest.

Stress Fractures

Stress fractures are the classic overuse injury. They occur when individuals are subjected to increased activity levels or changes in habits and training methods. Historically, stress fractures were first identified in the metatarsals of military recruits who were expected to endure arduous marches (march fracture syndrome). Stress fractures have been identified in most bones of the body, including femur, tibia, calcaneus, and metatarsals in runners; humerus in throwers; ribs in oarsmen; and wrists and L5 vertebrae in gymnasts.

Stress fractures are postulated to occur as a consequence of muscle fatigue. Not only do muscles cause locomotion, they also absorb shock. Eccentric muscle contraction, or controlled muscle lengthening, decelerates the body, absorbs shock, and diffuses stress away from bone. When muscles tire, this stress-shielding effect is negated and stress is transferred directly to bone. Repeated submaximal stress will cause bone as a material to fatigue. Microfractures result and may cause an achy discomfort. The traditional treatment of rest and stress protection permits these microscopic fractures to heal. Normal cellular bone healing mechanisms permit the bone to strengthen in response to increasing demands. If the bone's ability to heal itself is overwhelmed by repeated, unrelenting stress, these microfractures will coalesce, resulting in a gross, macroscopic fracture. Because stress fractures are initiated on a microscopic level, radiographs lack diagnostic sensitivity and have high false-negative rates, missing as many as 70% of these injuries. Radioisotope-labeled technetium pyrophosphate bone scans, which detect cellular bone formation, can identify a stress fracture at an earlier stage of its pathogenesis (Figure 28-23).

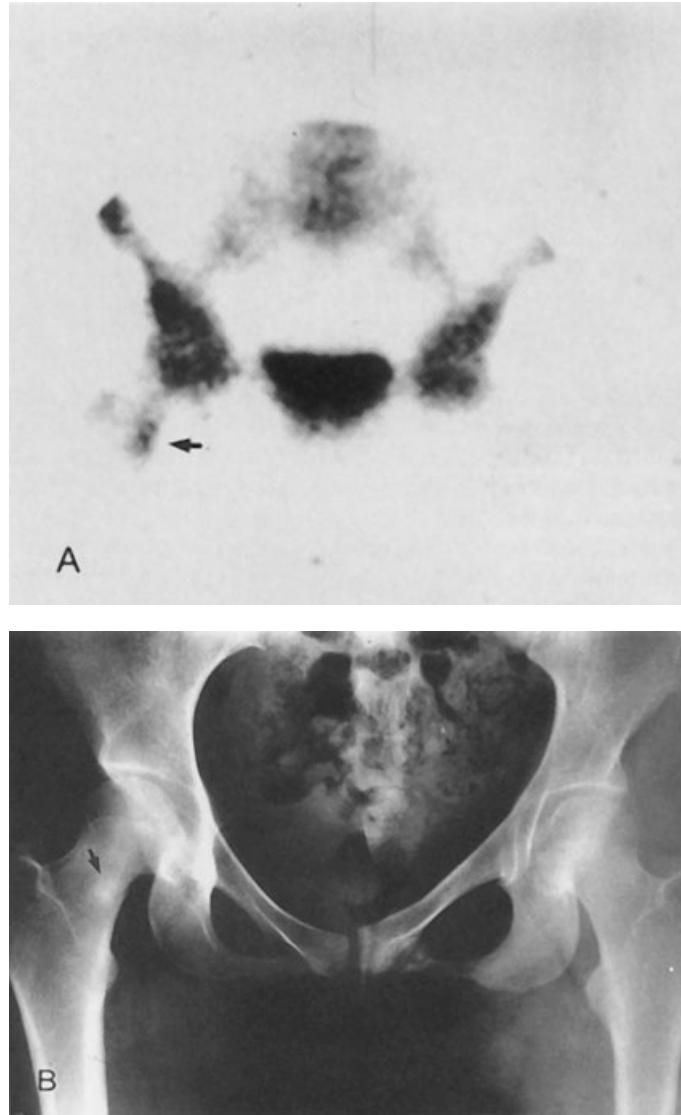

Figure 28-23 A, Femoral neck stress fracture detected by increased radioisotopic uptake on bone scan (*arrow*) 2 weeks before B, radiographic evidence of the fracture (*arrow*). (From Lawrence PF. *Essentials of Surgical Specialties*. 3rd ed. Philadelphia, PA: Lippincott Williams & Wilkins; 2007.)

Lateral Epicondylitis (Tennis Elbow)

Lateral epicondylitis, or tennis elbow, is an overuse injury of the wrist extensor muscle origin. This condition affects players of racquet sports, as well as laborers who use their hand in repetitive forceful gripping. Wrist extension is necessary for power grip (try to grip with your wrist flexed!).

The wrist extensor muscles also dissipate force when a handheld object is used in striking. In tennis elbow, the common wrist extensors are damaged and inflamed at their lateral humeral epicondyle origin. The majority of these injuries respond to nonoperative methods that include rest, heat, anti-inflammatory agents, wrist extensor muscle stretching, and antagonist (wrist flexor) strengthening exercises. In the few cases that are managed operatively, chronic granulation tissue is found in the origin of the extensor carpi radialis brevis and is resected.

Rotator Cuff Tendonitis (Shoulder Bursitis)

The glenohumeral joint of the shoulder is the most mobile joint in the body. The four rotator cuff muscles—subscapularis, supraspinatus, infraspinatus, and teres minor—all take broad origin from the scapular body and insert just lateral to the articular surface of the humeral head. These muscles act to stabilize the joint by pulling the humeral head into the shallow scapular glenoid fossa. The combined cross-sectional area of the rotator cuff musculature is equal to that of the deltoid muscle. Because cross-sectional area is directly related to muscle strength, it is interesting that the amount of shoulder muscle strength expended on joint stability through the rotator cuff is equal to that of the deltoid, which is responsible for joint mobility.

Rotator cuff tendonitis, or subacromial bursitis, is common to people involved in sports (e.g., swimmers, throwers) or who have jobs in which the arm is used overhead (e.g., mechanics). As the shoulder abducts away from the body, the rotator cuff muscles (especially the supraspinatus) contract under the coracoacromial arch. As the arm is raised, this arch becomes narrower, impinging on and mechanically irritating the tendons of the rotator cuff muscles. The subacromial bursa, which is a fluid-filled synovial sac, may become inflamed under these conditions of friction and can contribute to the pain. However, pathologic changes can also affect the tendon and run the gamut from edematous inflammation to calcific degeneration to tendon thinning and tearing (Figure 28-24). Painful inflammatory changes may also affect the subacromial bursa. It is difficult to distinguish which structure is painful, the bursa or the tendon proper. A rotator cuff tear may show weakness of shoulder external rotation strength. Pain can mask the reliability of strength testing. A shoulder arthrogram, ultrasound, or MRI scan can diagnose a rotator cuff tear with good dependability.

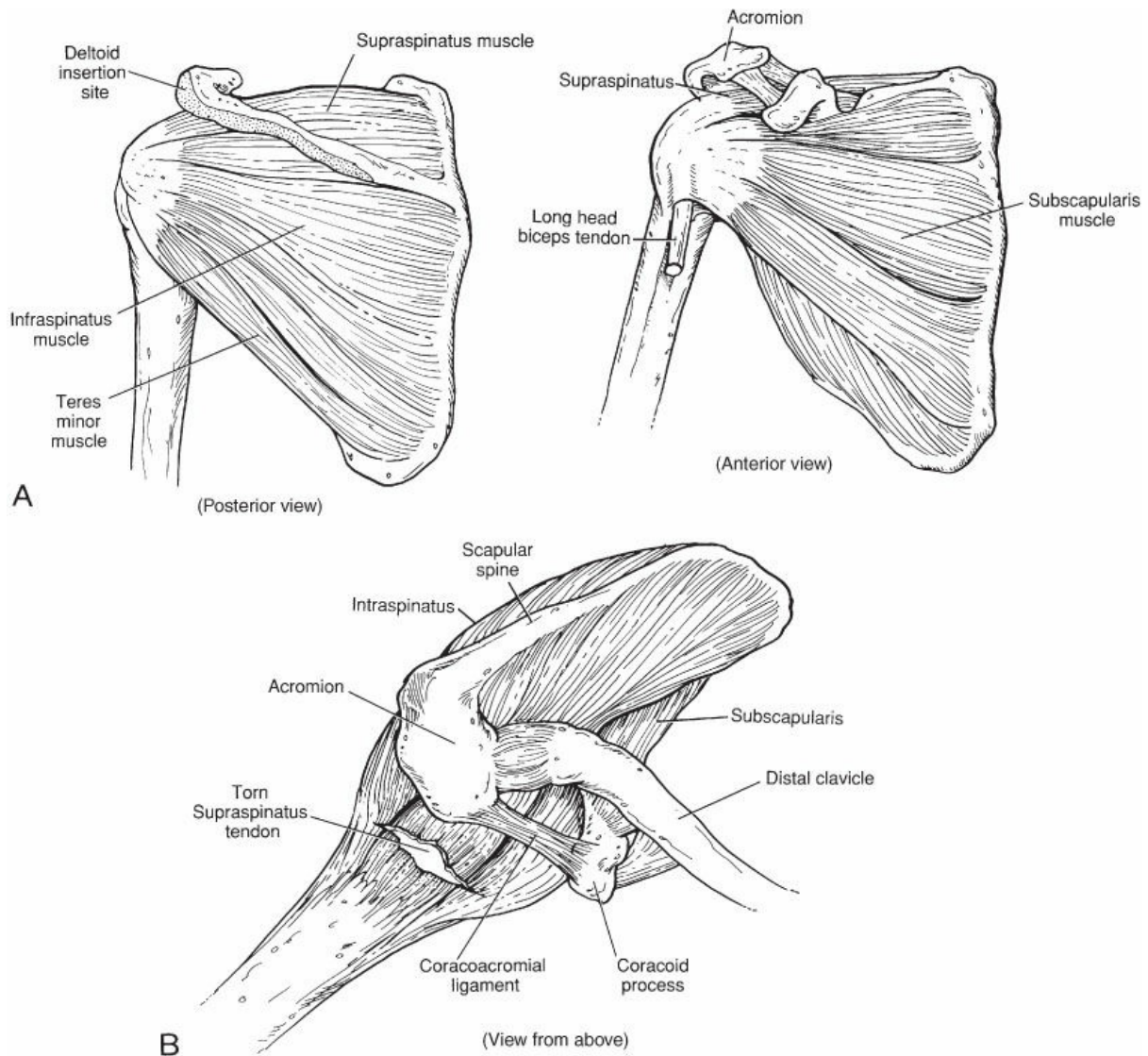

Figure 28-24 **A**, Viewed from the posterior and anterior perspectives, the cowl of rotator cuff muscles takes broad origin from the scapula and inserts close to the articular margin of the humeral head. The rotator cuff acts to pull the humeral head into the glenoid fossa as the arm is abducted away from the body. **B**, Viewed from its superior surface, the supraspinatus tendon is torn near its humeral insertion. The tear results from acromion and coracoacromial ligament attrition, when the shoulder is abducted and forward flexed. (**A**, Modified from American Academy of Orthopaedic Surgeons. *Athletic Training and Sports Medicine*. 2nd ed. Park Ridge, IL: American Academy of Orthopaedic Surgeons; 1991:235; **B**, Modified from Rowe CR. *The Shoulder*. New York, NY: Churchill Livingstone; 1988:142.)

Factors that contribute to rotator cuff pain include overuse, weakness, muscle imbalance, improper throwing technique, strenuous training techniques, and an unstable glenohumeral joint. Treatment consists of rest, eccentric rotator cuff strengthening exercises, and anti-inflammatory medication. Surgical decompression of the coracoacromial arch is indicated if the condition becomes chronic or if it is necessary to repair a torn rotator cuff tendon.

Plantar Fasciitis (Calcaneal Bursitis)

Plantar fasciitis is a problem common to runners. The plantar fascia is a thick, fibrous structure attached to the calcaneus that fans distally along the sole of the foot to envelop the metatarsal heads. It increases and stiffens the longitudinal arch of the foot during the propulsive toe-off phase of gait. When the inflexible plantar fascia is repeatedly impacted and stretched by running, it is injured at its calcaneal origin, becoming inflamed and painful. The inflammatory reaction can produce a traction spike of new bone, which on radiograph is called a heel spur. It is not clear how much of the heel pain can be attributed to the spur. Many patients who have had foot x-rays for other reasons have evidence of heel spurs but no symptoms of heel pain.

Classically, plantar heel pain is worse when gait is initiated in the morning, after sitting, or at the start of jogging. Contributory factors include both flat (planus) and high-arched (cavus) feet, toe or sand running, obesity, and improper shoe wear (e.g., slippers). Nonoperative treatment includes rest, medication, weight loss if applicable, proper shoe wear, heel padding, or cushioned shoe orthoses. If the condition has been of long duration, recovery may be slow. Surgical release of the plantar fascia from its calcaneal origin is reserved for the most recalcitrant cases.

Patellar Overload Syndrome

Anterior knee pain is common to sports participants. The patella is embedded in the quadriceps muscle and glides through the femoral groove. The patella functions much like a pulley to increase the mechanical efficiency of the quadriceps in extending the knee joint. When the patella is abnormally loaded or malaligned, abnormal patellar wear and irritation can produce chondromalacia, or cartilage (*chondro-*) softening (*malacia*).

Patellofemoral knee pain is located anteriorly and is aggravated by climbing or descending stairs and hills, squatting, kneeling, arising from a chair, or after prolonged sitting. These activities all stress the knee extensor (quadriceps) mechanism. As the quadriceps muscle is inhibited by the discomfort, it may atrophy. Nonoperative treatment is often effective. Avoidance of aggravating activities and anti-inflammatory medications and the use of patellar orthotics known as “knee sleeves” are effective treatment adjuncts. Straight-leg raising and quadriceps-strengthening exercises are important to successful rehabilitation. Quadriceps exercises over a full arc of motion are to be avoided because they place excessive load on the patella and exacerbate the condition. The diagnosis of chondromalacia should be reserved for injury to the articular cartilage observed either by MRI or by arthroscopy.

Exercise Compartment Syndrome (Shin Splints)

Shin splints are leg pain that is intensified during exercise. In recreational runners, the pain is usually localized to the anterior leg compartment (see Figure 28-22) containing the tibialis anterior, extensor digitorum, and extensor hallucis longus muscles. In competitive runners, the pain often emanates from the distal medial leg in the deep posterior compartment musculature (posterior tibialis, flexor digitorum, and flexor hallucis longus). Intramuscular pressures increase during contraction, which decreases blood flow. Muscle perfusion therefore occurs primarily during muscle relaxation. Sustained increases in compartment pressure decrease muscle perfusion, producing pain, and the cessation of exercise. This phenomenon is known as an exercise compartment syndrome. When measured, compartment pressures can increase to well over 100 mm Hg with exercise. In the asymptomatic individual, pressures return to normal levels very rapidly during periods of rest. In patients with exercise compartment syndromes, interstitial tissue pressures fall off slowly and have a delayed

return to normal values. Tibia stress fractures, periostitis, nerve entrapment, and fascial muscle hernias have a similar clinical presentation. The diagnosis of exercise-related compartment syndrome is based on objective pressure measurements. When conservative treatments (e.g., rest, cushioned shoe orthotics, and changes in training patterns and running surfaces) fail, the condition can be successfully treated with a surgical fasciotomy of the involved leg compartment.

Sprains

A sprain is a ligament injury. Ligaments are collagenous structures that originate from and insert on bone. Ligaments stabilize joints, and they are injured under tensile or stretching loads. Sprains are classified according to the three grades of damage. Grade I sprains exhibit microscopic ligament damage, which produces ligament tenderness but no change in joint stability when the joint is subjected to stress. Grade II sprains show a greater degree of damage, with rupture of entire fascicles of ligament collagen. The ligament is in macroscopic continuity but is stretched or partially torn and therefore demonstrates joint laxity when stressed. There is a firm end point on clinical testing. When grossly disrupted with total loss of joint stability, the ligament injury is classified as a grade III sprain.

Ankle Sprains

The lateral ankle ligaments are the most commonly sprained ligaments in the body. The lateral ankle is supported by three discrete ligaments: the anterior talofibular, calcaneofibular, and posterior talofibular ligaments (Figure 28-25). Because the longer fibular malleolus buttresses the ankle from abduction or eversion stress, the broad deltoid ligament that connects the medial tibial malleolus to the talus is not commonly injured.

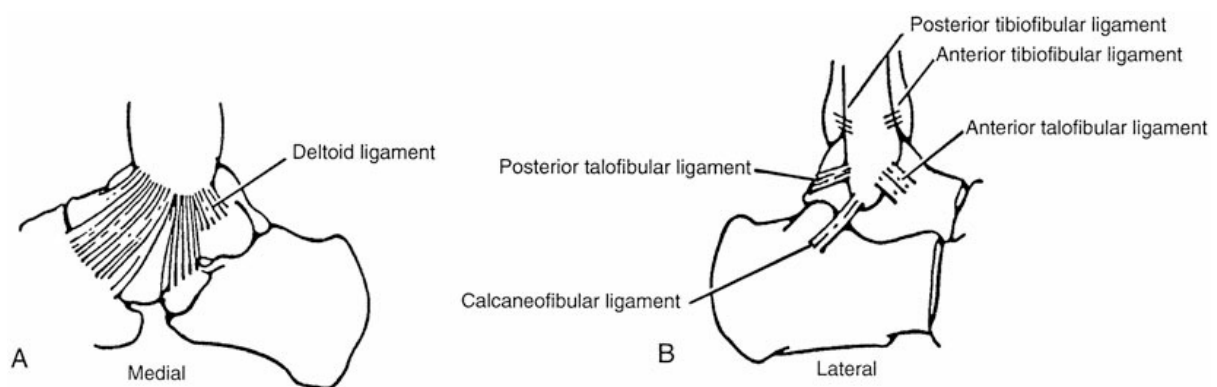

Figure 28-25 A, Extensive medial deltoid ligament of the ankle. B, The lateral ankle is supported by three discrete ankle ligaments. The most commonly sprained anterior talofibular ligament, the calcaneofibular, and the posterior talofibular ligaments. The anterior talofibular ligament resists anterior translation of the ankle (anterior drawer test); the calcaneofibular resists inversion stress (talar tilt). (Modified with permission from Wilson FC, ed. *The Musculoskeletal System: Basic Processes and Disorders*. 2nd ed. Philadelphia, PA: JB Lippincott; 1983.)

When the ankle is subjected to an inversion stress, the anterior talofibular ligament is the first lateral ligament to be torn. With more severe injury, the calcaneal-fibular ligament will also be disrupted. These two

ligaments resist anterior talar displacement on the tibia (anterior drawer test, Figure 28-26) and abnormal inversion talar tilt, respectively.

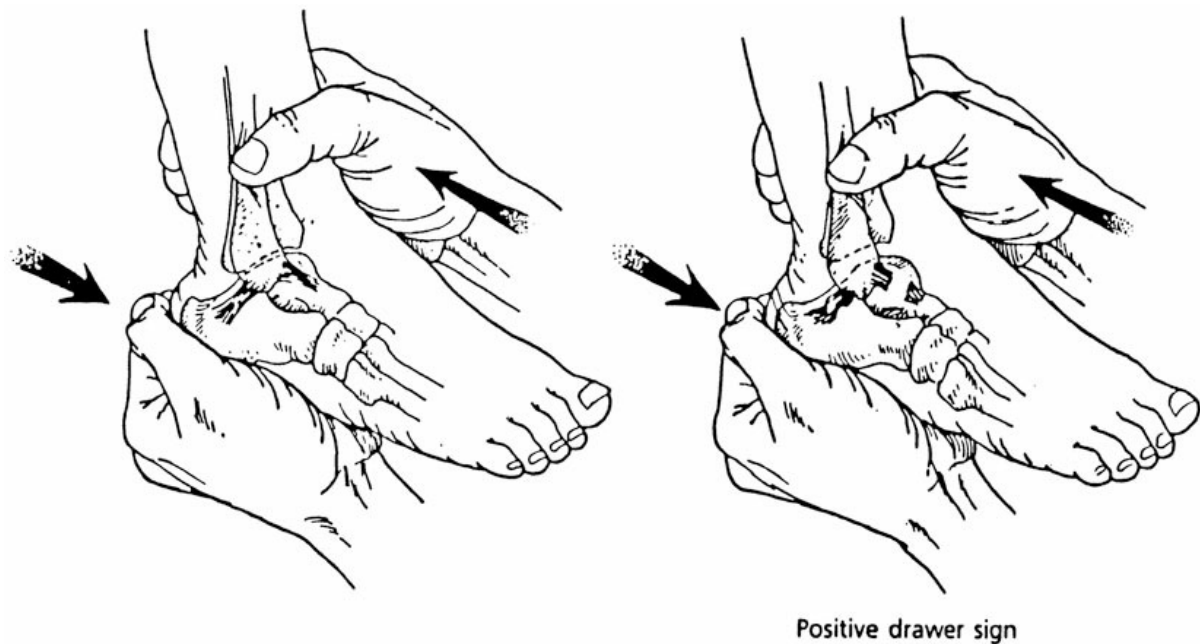

Figure 28-26 Anterior drawer test. The anterior talofibular ligament resists anterior ankle stress. The anterior drawer test is positive when this ligament is disrupted and will detect excessive anterior translation of the foot on the leg. (Reprinted with permission from American Academy of Orthopaedic Surgeons. *Athletic Training and Sports Medicine*. 2nd ed. Park Ridge, IL: American Academy of Orthopaedic Surgeons; 1991:414.)

The diagnosis of a lateral ankle ligament sprain and its severity is determined by the extent of ligament tenderness and by manual and radiographic stress tests. Treatment consists of ice, elevation, compressive wraps, and early weight bearing. Primary surgical ankle ligament repair is rarely indicated because most ankle sprains have no residual joint instability and the outcomes of early versus late ankle reconstruction are similar. Ligaments contain proprioceptive nerve endings that are also injured by a sprain. Recurrent ankle sprains may be the result of inadequate proprioceptive feedback, and thus, balance board proprioceptor retraining is an effective component of ankle rehabilitation.

Knee Ligament Sprains

The knee is situated between the two largest bones, the femur and the tibia, and is spanned by the body's strongest muscles, the quadriceps and hamstrings. In general terms, the knee is stabilized by four ligaments: the two collateral ligaments that resist varus and valgus stress and the two cruciate ligaments that primarily resist AP motion (Figure 28-27).

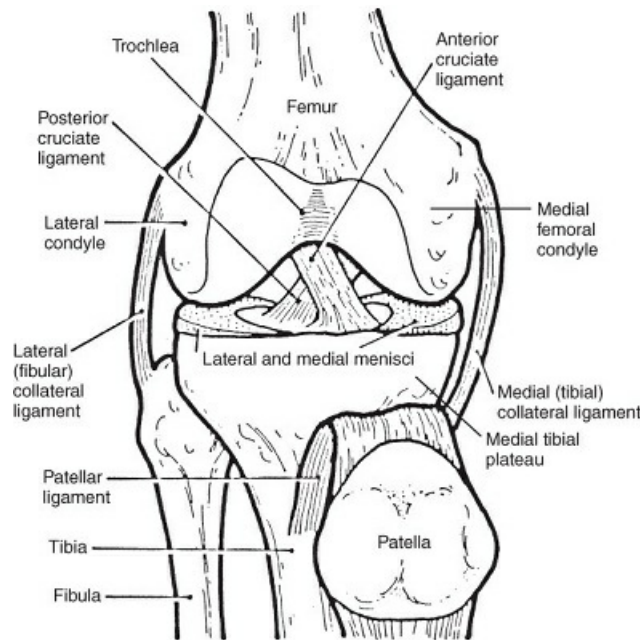

Figure 28-27 Knee joint stability depends on the two collateral and cruciate ligaments. The medial collateral ligament is broad and large and resists varus or abduction stress. The anterior cruciate ligament resists anterior tibial translation, whereas the posterior cruciate prevents posterior tibial shear. (From Lawrence PF. *Essentials of Surgical Specialties*. 3rd ed. Philadelphia, PA: Lippincott Williams & Wilkins; 2007.)

The collateral ligaments are usually damaged by trauma. The anterior cruciate ligament (ACL) can be injured in isolation in twisting with hyperflexion or hyperextension noncontact modes. The ACL is the only one of the four ligaments that is intrasynovial. In patients with bloody effusions (hemarthrosis) following knee injury, 70% have an ACL injury. In those with an acute ACL tear, 50% have a concomitant meniscus tear. The medial collateral ligament and ACL are frequently injured in combination from a valgus stress (e.g., as occurs from a blow to the lateral thigh). When a collateral ligament is severely injured, the knee joint capsule and synovial lining are disrupted. The knee may not contain an effusion because hemorrhage leaks through the torn capsule.

Collateral ligament damage can be detected by local tenderness, pain, and laxity when the knee is manually stressed in a mediolateral (varus/valgus) plane. Laxity tests of an injured knee are always judged in comparison to the normal side. Valgus force on the knee will stress the medial collateral ligament, whereas varus force will test the integrity of the lateral collateral ligament. Full knee extension places the joint in a position of maximal geometric stability. Joint laxity in knee extension therefore implies a greater degree of collateral ligament damage. Subtle differences between the laxity on the normal side and that on the injured side can best be detected with the knee at 20° of flexion.

The **anterior drawer test** is used to evaluate cruciate ligament integrity. With the knee flexed 45°, the tibia is pulled forward like a drawer (Figure 28-28). If there is abnormal anterior tibial translation, the anterior drawer test suggests that the anteromedial fibers of the ACL are torn. Conversely, abnormal posterior tibial translation to a posteriorly directed tibial force indicates a posterior cruciate ligament (PCL) injury. Anterior knee laxity may be better appreciated in the 20° knee-flexed position, which is called the Lachman test. This suggests injury to the posterolateral fibers of the ACL.

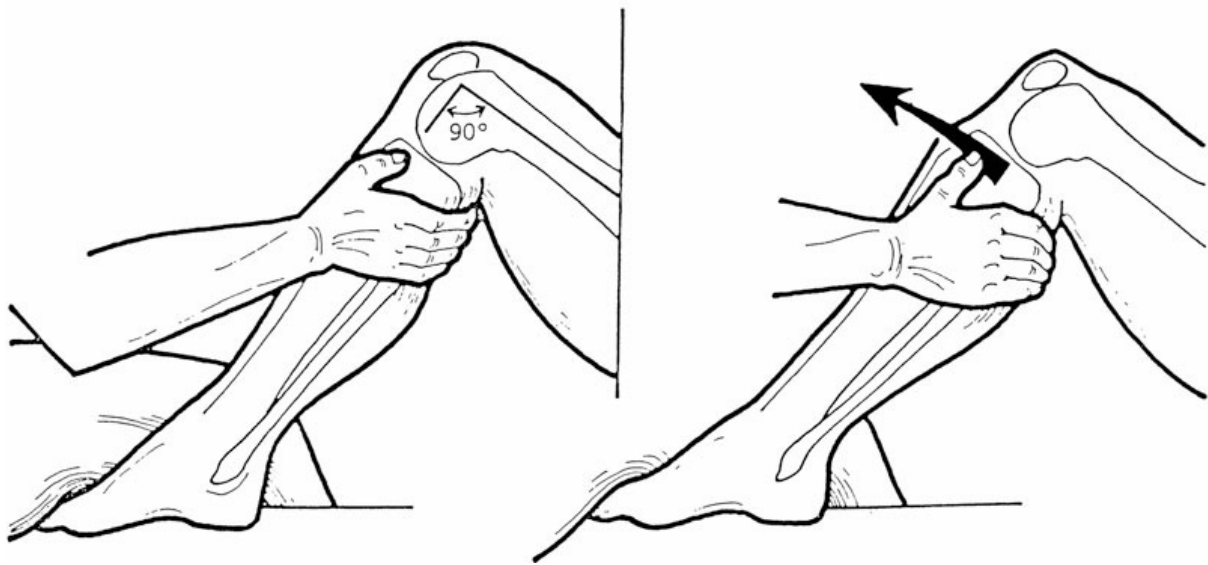

Figure 28-28 The anterior drawer test is performed with the foot stabilized and the knee flexed 90°. With the examiner's thumb placed on the joint line, the tibia is pulled anteriorly. Excessive anterior tibial shift suggests that the anterior cruciate ligament is incompetent. The contralateral side can be used as a comparative reference. A similar test performed in 20° of knee flexion is called the Lachman test and is more sensitive in the evaluation of acute injuries. (From Lawrence PF. *Essentials of Surgical Specialties*. 3rd ed. Philadelphia, PA: Lippincott Williams & Wilkins; 2007.)

Isolated medial collateral ligament injuries heal well with immobilization in a hinged cast-brace, which protects the knee from valgus stress. An ACL injury is disabling to most athletes. With cutting and twisting movements, the knee will transiently sublux and give way. PCL-deficient knees are associated with patellar overload and arthritis, because the quadriceps muscle attempts to compensate for increased posterior tibial displacement. The less stout lateral collateral ligament (LCL) is often injured in conjunction with one of the two cruciate ligaments. Acute repairs of combination knee ligament injuries should be strong enough to tolerate early motion to prevent the common postoperative complication of joint stiffness.

The indications for surgical ligament repair and reconstruction are controversial. In general, younger patients whose activities cause symptoms of instability are candidates for surgery. The ACLs heal poorly and are generally reconstructed with soft tissue autografts from the patellar tendon, hamstrings tendon, or fascia lata.

Meniscal Injury

The knee joint is minimally constrained by virtue of its bony geometry. The medial and lateral meniscal fibrocartilages increase joint surface contact and aid in joint stability. In stance, the menisci transmit 40% to 60% of the weight-bearing load placed across the joint. The menisci also assist with joint lubrication and hyaline cartilage nutrition. The menisci move anterior to posterior as the knee is flexed. In flexion, the menisci are trapped between the femoral condyle and the tibial plateau. If a twisting, rotatory motion occurs when the knee is flexed, the menisci may split longitudinally (Figure 28-29C and D). Meniscal tissue loses hydration and becomes more brittle with age. Shearing, horizontal cleavage tears not seen on the meniscal surface are

frequently found in older patients (Figure 28-29A).

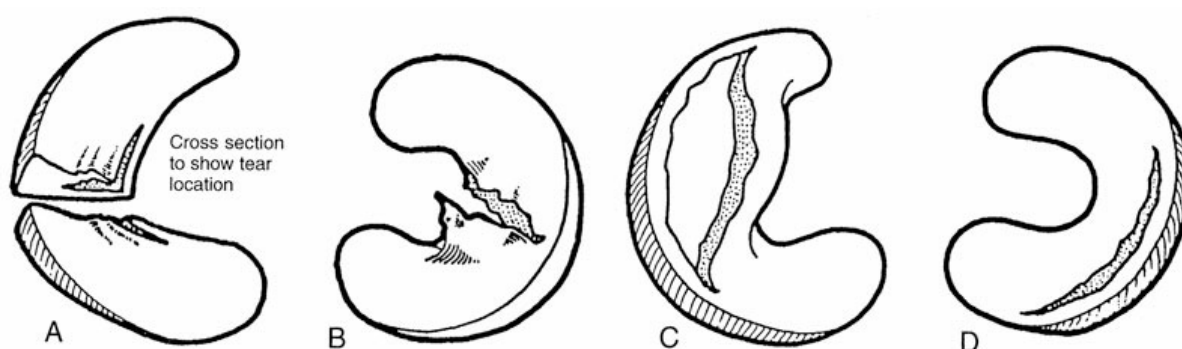

Figure 28-29 Meniscal tears. A, Degenerative horizontal tear. B, Radial tear. C, Displaced bucket handle tear. D, Longitudinal tear. (Reprinted with permission from American Academy of Orthopaedic Surgeons. Athletic Training and Sports Medicine. 2nd ed. Park Ridge, IL: American Academy of Orthopaedic Surgeons; 1991:365.)

Patients with meniscal pathology may have pain and tenderness localized to the joint line (i.e., the palpable gap between femur and tibia). There may be recurrent effusion. A history of painful giving way suggests a tear located in the posterior portion of the meniscus. Symptoms of intermittent joint locking occur with displaceable and bucket handle tears (Figure 28-29C), in which the torn component of the meniscus becomes trapped between the condyle and acts as a mechanical block to joint motion.

Clinical examination should check for loss of terminal extension (locking), localized joint line tenderness, and provocative test for displaceable meniscus (McMurray's test). McMurray's test involves flexion of the knee to 90°, followed by internal rotatory movements of the tibia, and then followed by extension into valgus. The test is repeated with tibial rotation in the opposite direction followed by extension into varus. The test tries to trap a displaceable fragment of the meniscus between the articular surfaces of the tibia and femur. The test is positive if the patient experiences joint line pain and the examiner feels a snap or rub at the joint line.

Longitudinal tears (Figure 28-29D) in the peripheral third of the meniscus will heal when repaired, because this zone is well vascularized. Total meniscectomy leads to the slow development of tibiofemoral arthritis. Irreparable and displaceable meniscal tears causing mechanical symptoms are best treated by arthroscopy and partial excision of the meniscus, leaving the stable, untorn meniscus in situ. Meniscal surgery is performed arthroscopically because it is less traumatic, more precise, and can be performed on an outpatient basis.

Acromioclavicular (Shoulder) Separation

In addition to the glenohumeral articulation, the shoulder is composed of three other joints: the acromioclavicular, sternoclavicular, and scapulothoracic articulations. The acromioclavicular joint rotates approximately 20° with flexion and extension of the shoulder. It is stabilized in this AP (horizontal) plane by the acromioclavicular ligaments (see Figure 28-1). In the craniocaudal direction (coronal plane), the joint is constrained by the stronger coracoclavicular ligaments.

The acromioclavicular joint is injured after a blow or fall onto the point (acromion) of the shoulder. The

scapular acromion is driven caudally, whereas the clavicle remains fixed to the chest. If the acromioclavicular ligaments alone are torn and the coracoclavicular ligaments stretched, the injury is classified as grade II; the clavicle is partially displaced (subluxed) from the acromion (see Figure 28-1C). This may not be obvious but can be determined by stress radiographs taken with weights strapped to the patient's wrists. The distance between the clavicle and the coracoid process will be widened on the affected side. When both acromioclavicular and coracoclavicular ligaments are disrupted (grade III), the joint will be dislocated. The distal clavicle will be elevated above the acromion, which is obvious to inspection (see Figure 28-1B). Treatment of a grade III shoulder separation is controversial. Both surgical and nonsurgical methods yield functional results.

Gamekeeper's Thumb

The ulnar collateral ligament of the thumb metacarpophalangeal (MCP) joint is a critical structure because it stabilizes the thumb during grip and index finger pinch. As the thumb is out of the plane of the hand, this ligament is vulnerable to abduction stress. It is injured in skiers who fall while still gripping their pole or in ball handling sports (Figure 28-30). Loss of the stabilizing effect of the thumb MCP ulnar collateral ligament renders pinch weak and painful. To stress test the ligament, the thumb MCP joint is positioned in 35° of flexion to relax the volar plate and the short thumb flexor. The adductor pollicis aponeurosis may be interposed between the ligament and the proximal phalanx, and this can prevent ligament healing. Ligament exploration with repair or reattachment is performed. Good clinical results are also reported with use of a hand-based adduction splint for 6 weeks.

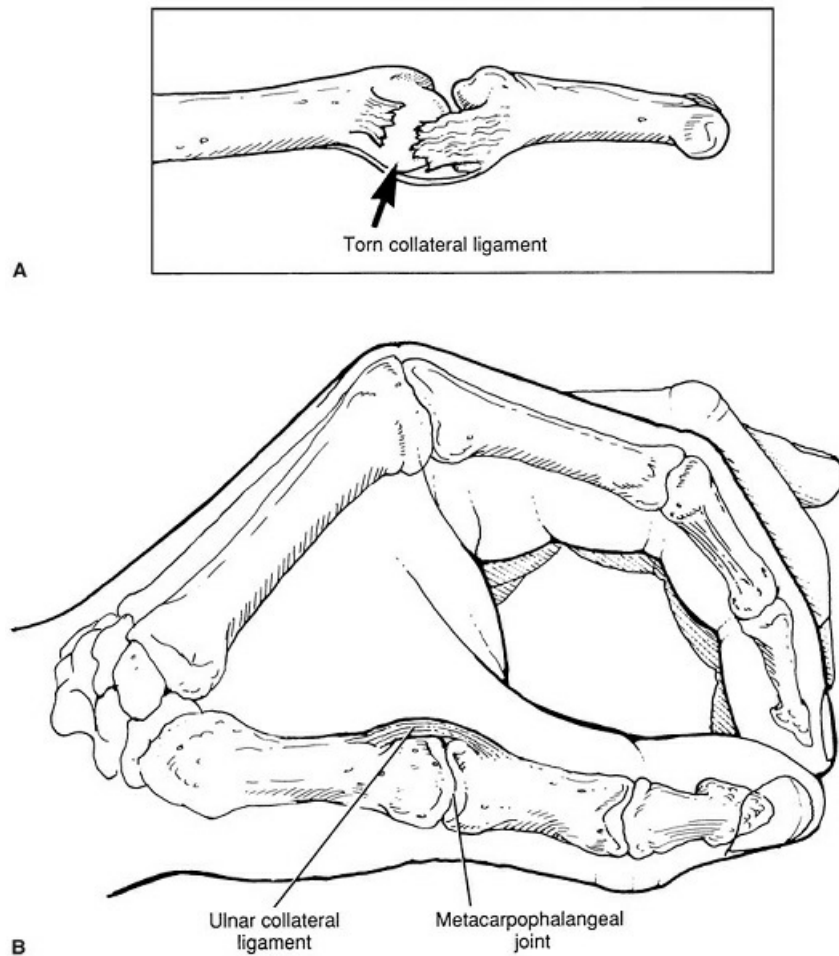

Figure 28-30 A, Lateral depiction of a torn collateral ligament metacarpophalangeal joint. B, The ulnar collateral ligament of the thumb metacarpophalangeal joint is critical to opposable thumb function. Injury to this ligament (gamekeeper's thumb) renders the thumb unstable and weakens its contribution to pinch and grip strength. (From Lawrence PF. *Essentials of Surgical Specialties*. 3rd ed. Philadelphia, PA: Lippincott Williams & Wilkins; 2007.)

Mallet (Baseball) Finger

A sudden blow causing flexion to the tip of an extended finger can cause rupture of the digital extensor tendon. The finger distal interphalangeal (DIP) joint is in a flexed position, and the patient cannot actively extend this joint (Figure 28-31). This injury heals well if splinted in full DIP extension for 6 weeks.

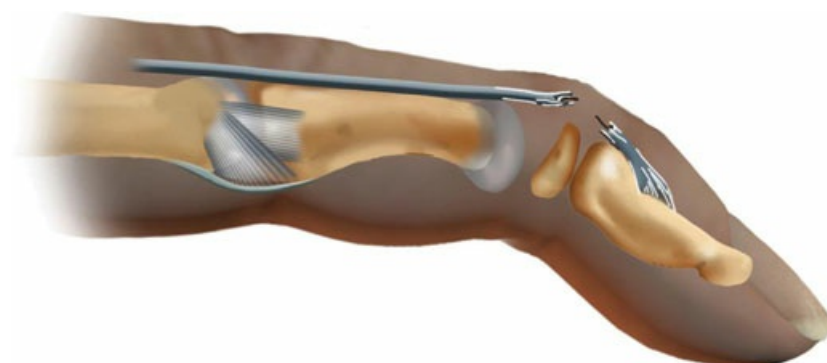

Figure 28-31 Mallet or baseball finger, which results from rupture of the extensor tendon. (Reprinted with permission from Brinker MR. Review of *Orthopaedic Trauma*. 2nd ed. Philadelphia, PA: Lippincott Williams & Wilkins; 2013.)

Boxer's Fracture

The index and long finger metacarpals have limited mobility and act as rigid posts for the fine precision work of the hand. In contrast, the ring and little finger metacarpals are more mobile and are important to power grip because motion is needed for these fingers to surround an object. For a fist to impart maximal kinetic energy, the more rigid radial side of the fist should strike the object. When the ulnar fist strikes an object, the little finger metacarpal neck often fractures (**boxer's fracture**). With marked amounts of fracture angulation ($>45^\circ$), closed reduction and plaster immobilization is the preferred and usually successful treatment. Occasionally, percutaneous pins may be required to stabilize a very unstable fracture.

Achilles Tendon Rupture

Achilles tendon ruptures occur in the middle-aged athlete who stresses the tendon beyond its tolerance. Systemic and local steroid injections weaken tendinous tissue and predispose it to rupture. With an Achilles tendon rupture, the athlete feels a severe pain in the calf. There may be swelling, ecchymosis, and sometimes a palpable gap between tendon ends. Active plantar flexion of the ankle is weak but present because the tibialis posterior and long toe flexors are still functional.

The **Thompson test** (Figure 28-32) verifies whether the gastrocnemius–soleus complex is intact. With the patient lying prone and the foot hanging free over this end of the stretcher, the examiner squeezes the calf muscle belly. Normally, the foot plantar flexes. Lack of plantar flexion indicates that the Achilles tendon is torn. The diagnosis can be easily confirmed by ultrasound.

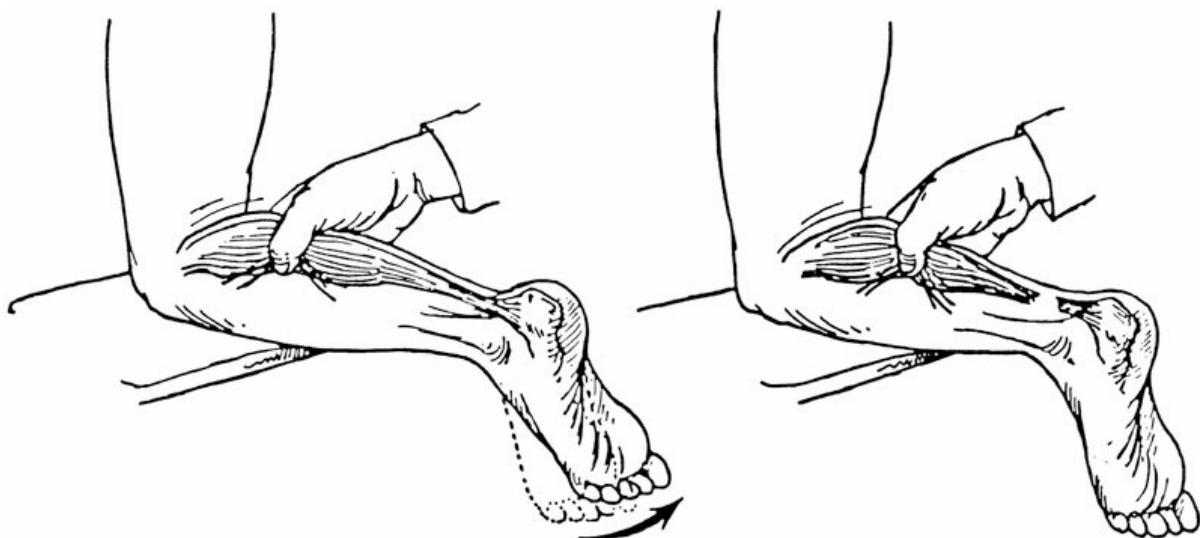

Figure 28-32 The Thompson test will provoke ankle plantar flexion when the gastrocnemius–soleus Achilles tendon complex is intact. Absence of this response indicates a tear of the Achilles tendon. (From Lawrence PF. *Essentials of Surgical Specialties*. 3rd ed. Philadelphia, PA: Lippincott Williams & Wilkins; 2007.)

Nonoperative treatment in a long leg cast with the foot in plantar flexion permits excellent tendon healing. This method is cumbersome. Surgical treatment may be more expeditious for athletes. Both types of treatment are effective.

Turf Toe

Turf toe is a hyperextension injury to the great toe metatarsophalangeal (MTP) joint (Figure 28-33). The flexor hallucis brevis tendon is ruptured either at its proximal phalangeal insertion or by a fracture of its sesamoid bones. The plantar plate may also be torn. The injury occurs during football pile-ups, in which a player falls on the posterior aspect of a prone player's foot, hyperextending the great toe. The injured player experiences exquisite plantar great toe pain exacerbated by passive extension of the MTP joint. The toe-off, propulsive phase of gait is painful. Treatment consists of rest, taping of the toe in plantar flexion, and the use of a stiff forefoot, in-shoe orthosis. Untreated turf toe has been implicated as the cause of great toe MTP arthritis and loss of extension known as hallux rigidus.

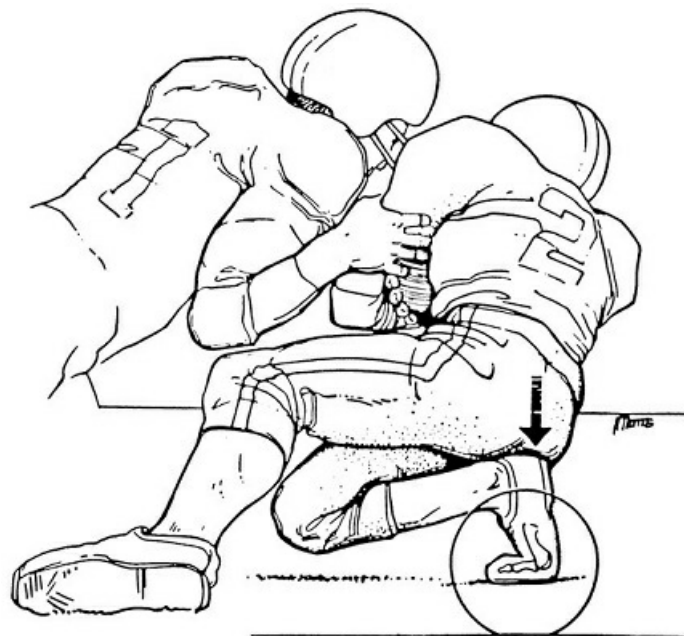

Figure 28-33 A turf toe injury occurs from hyperdorsiflexion of the great toe metatarsophalangeal joint and ruptures the flexor hallucis brevis mechanism through the tendon or its sesamoid bone. (Reprinted with permission from Rodeo SA, O'Brien S, Warren RF, Barnes R, Wickiewicz TL, Dillingham MF. Turf toe: an analysis of metatarsophalangeal joint sprains in professional football players. *Am J Sports Med.* 1990;18:280–285.)

Myositis Ossificans

Bone deposited in a muscle after a blunt injury is known as traumatic myositis ossificans (Figure 28-34). When a deep muscle (often the quadriceps) is contused, the muscle closest to bone has the greatest amount of direct damage. Either a metaplasia of muscle cells or a release of osteogenic material from the underlying bone causes bone to form within the injured muscle. Early symptoms are deep muscle tenderness and loss of joint motion. The condition is self-limited and may be decreased by nonsteroidal anti-inflammatory agents. If the

lesion is large or causes mechanical problems, surgical excision is indicated. When a lesion is resected early (i.e., before 18 months), there is a high rate of recurrence. A systemic form of myositis ossificans occurs in patients with traumatic paralysis or extensive burns.



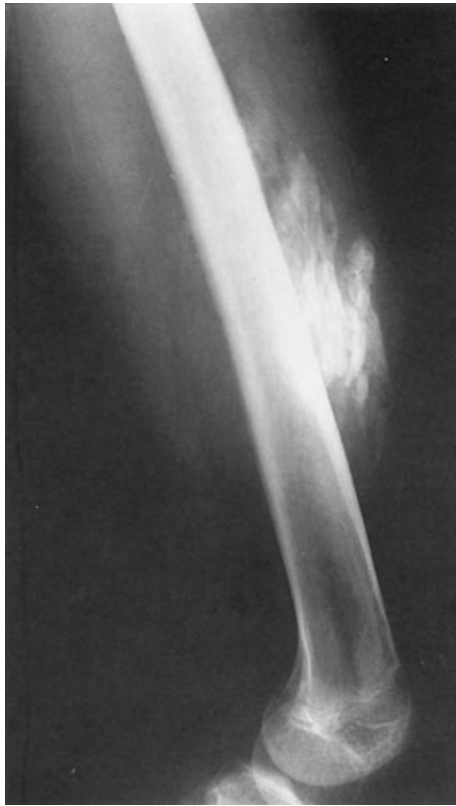

Figure 28-34 Myositis ossificans. Bone deposition in the quadriceps muscle after an anterior thigh contusion. (From Lawrence PF. *Essentials of Surgical Specialties*. 3rd ed. Philadelphia, PA: Lippincott Williams & Wilkins; 2007.)

PEDIATRIC MUSCULOSKELETAL PROBLEMS

The term **orthopedic** is derived from the Greek word for straight, *orthos*, and the word for child, *pais*. The diagnosis and treatment of pediatric deformities thus represent the origin of the specialty of orthopedics. This section deals with common pediatric musculoskeletal disorders.

LOWER LIMB TORSION: IN-TOEING AND OUT-TOEING

The most common childhood “deformities” are actually normal variations of musculoskeletal development. Flat feet, bowlegs, knock-knees, in-toeing, and out-toeing are commonly seen in young children but are unusual in adolescence. Because these conditions seem to resolve spontaneously, they must be considered part of the natural process of skeletal growth and development. The first 2 years of life are a remarkable period of physical growth. The average child attains almost half of its adult size and stature during these first 2 years. Body structure also changes radically as the skeletal frame is subjected to the demands of locomotion and bipedal gait.

The common rotational deformities of in-toeing and out-toeing can be ascribed to one of three lower limb

sites: the femur (anteversion or retroversion), the tibia (internal or external torsion), or the forefoot (metatarsus adductus). Although rotational variations may run in families, the most common cause is the intrauterine positioning (Figure 28-35). Certain sleeping or sitting postures may accentuate these conditions and delay their resolution. Femoral version describes the anatomic relationship of the femoral head and neck with the femoral shaft. The femoral neck is offset from the shaft in the coronal plane. This relation, called femoral anteversion, is seen if one looks down the shaft of the femur as one would a gun barrel: the femoral neck is canted an average of 10° to 15° anterior (Figure 28-36). At birth, femoral anteversion averages about 40° . It decreases to 10° by adulthood, with most of the change occurring in the first 3 years of life (Figure 28-37).

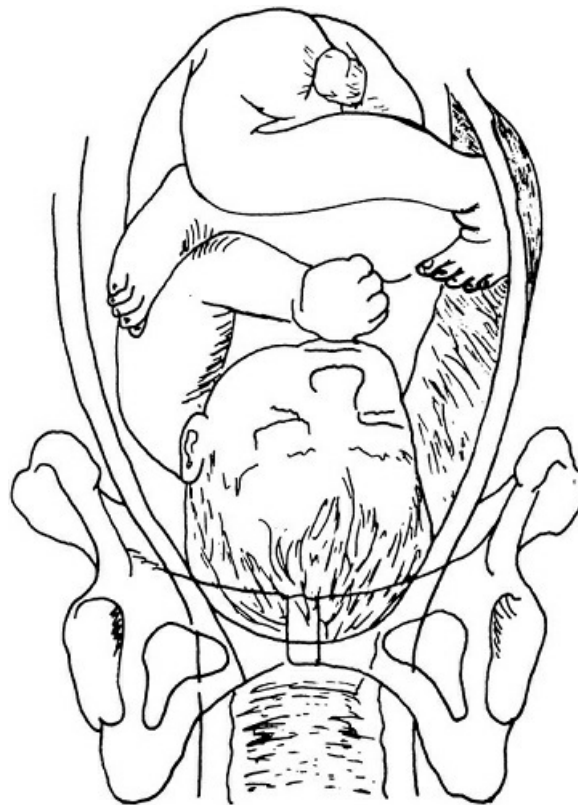

Figure 28-35 Cramped intrauterine confines often mold the child's plastic bone structure. Note that in utero fetal posture forces the tibias to be internally rotated and the forefeet adducted. (From Lawrence PF. *Essentials of Surgical Specialties*. 3rd ed. Philadelphia, PA: Lippincott Williams & Wilkins; 2007.)

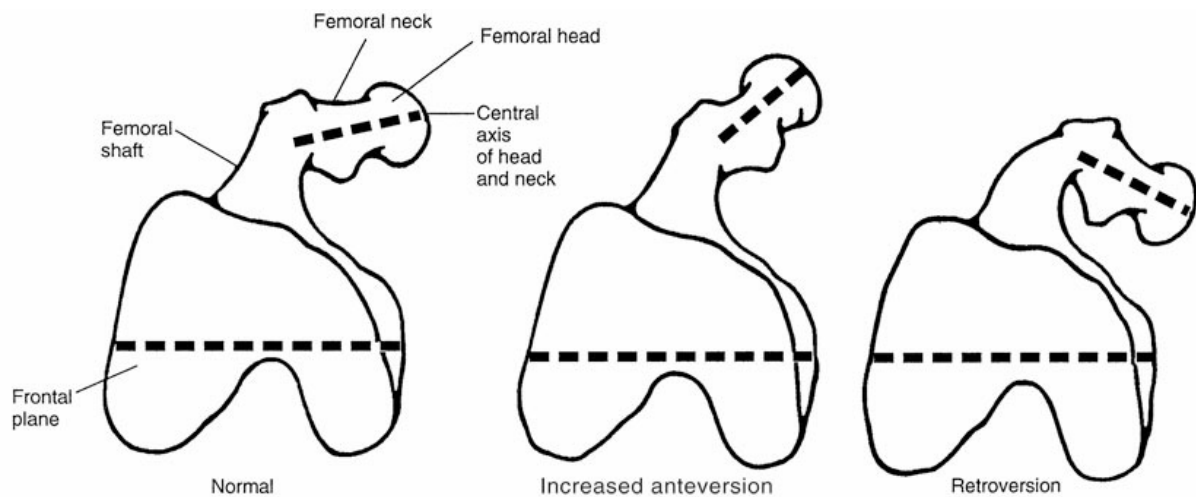

Figure 28-36 Femoral neck version or torsion as seen from the distal femoral condyles. (Reprinted with permission from Wilson FC, ed. *The Musculoskeletal System: Basic Processes and Disorders*. 2nd ed. Philadelphia, PA: JB Lippincott; 1983.)

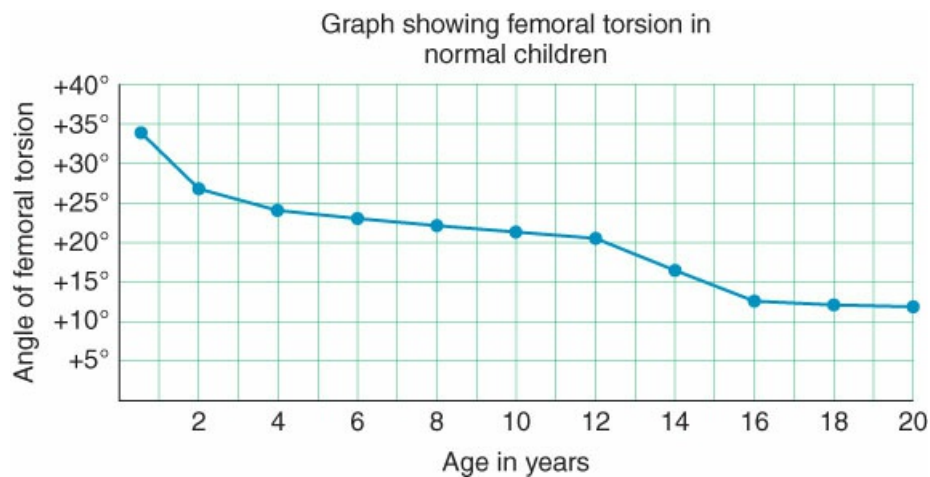

Figure 28-37 The average amount of femoral anteversion decreases from about 40° at birth to the normal 10° in adulthood. The most dramatic change occurs within the first 2 years of life. (Reprinted with permission from Dunlap K, Shands AR, Hollister LC, et al. A new method for determination of torsion of the femur. *J Bone Joint Surg*. 1953;35(2):289–311.)

All rotational deformities are best evaluated with the child placed prone. Femoral anteversion is present when medial or inward rotation of the femur is in excess of 30° more than external femoral rotation (Figure 28-38). When external (outward) femoral rotation is excessive, femoral retroversion is present.

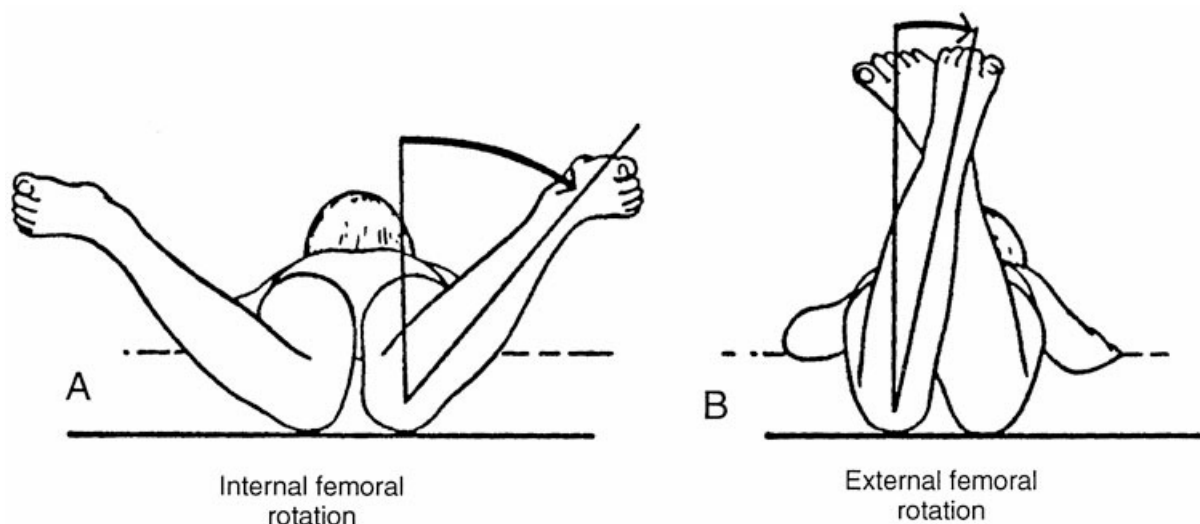

Figure 28-38 Clinical evaluation of a patient with in-toeing caused by femoral anteversion. A, Internal femoral rotation is in greater excess than in part B. B, External femoral rotation. (Reprinted from Staheli L. Rotational problems of the lower extremities. *Orthop Clin North Am.* 1987;18:506. Copyright © 1987 Elsevier.)

When the prone child is viewed from above with his or her knee flexed, the angle that the sole of the foot makes with the thigh (i.e., the thigh-foot angle) allows for assessment of internal versus external tibial torsion (Figure 28-39A). The normal lateral border of the foot is straight. If it is curved inward or its lateral border is convex, metatarsus adductus is present (Figure 28-39B). If the foot is flexible and can be passively corrected to neutral alignment, treatment is probably unnecessary. When the deformity is rigid, corrective serial casting is beneficial. Metatarsus adductus is often associated with internal tibial torsion. Both result from fetal positioning, the latter being the most common cause of rotational lower extremity problems (see Figure 28-35).

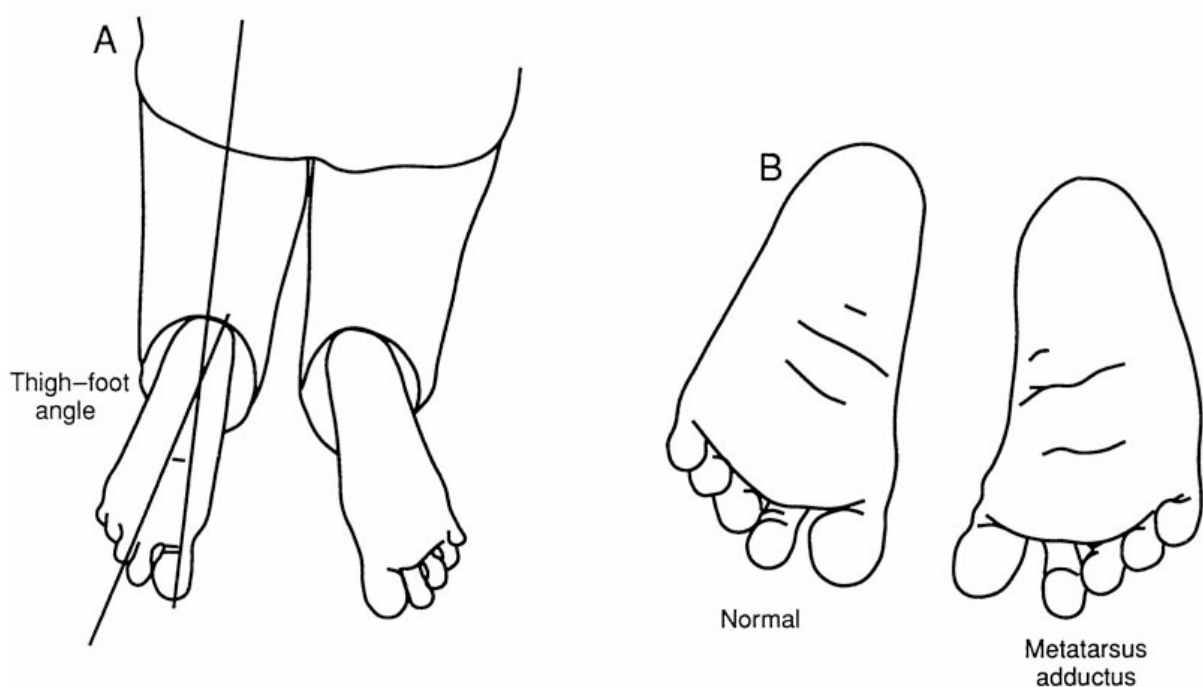

Figure 28-39 A, External tibial torsion is detected by a thigh–foot angle pointed away from the midline. B, Metatarsus adductus as a cause of in-toeing is noted by a convex lateral foot border. If the foot cannot be passively corrected to neutral, the deformity is rigid and may require serial casts for correction. (Reprinted from Staheli L. Rotational problems of the lower extremities. *Orthop Clin North Am.* 1987;18:506. Copyright © 1987 Elsevier.)

As the skeleton adapts to growth and bipedal posture, these torsional “deformities” resolve. A slight amount of in-toeing has been noted in the better athletes. In-toeing is advantageous during cutting maneuvers because a limb that is internally rotated will be aligned with the intended change of direction and is more effective in push-off acceleration.

ANGULAR LIMB DEFORMITIES: BOWLEGS AND KNOCK-KNEES

Angular lower limb alignment, bowlegs and knock-knees (genu varum and valgum; see Figure 28-9), are another common cause for an orthopedic consultation. For most children, these conditions represent the spectrum of normal development. It is rare for limb malalignment to persist and cause functional or cosmetic impairment sufficient to require surgical intervention. Normal, nonambulatory infants have physiologic bowlegs with tibiofemoral angles of 20° or more of varus (bow). At approximately 18 months of age, the angle corrects as the femur and tibia become collinear. After 3 years of age, the limbs assume the normal adult alignment of 7° of skeletal valgus (Figure 28-40).

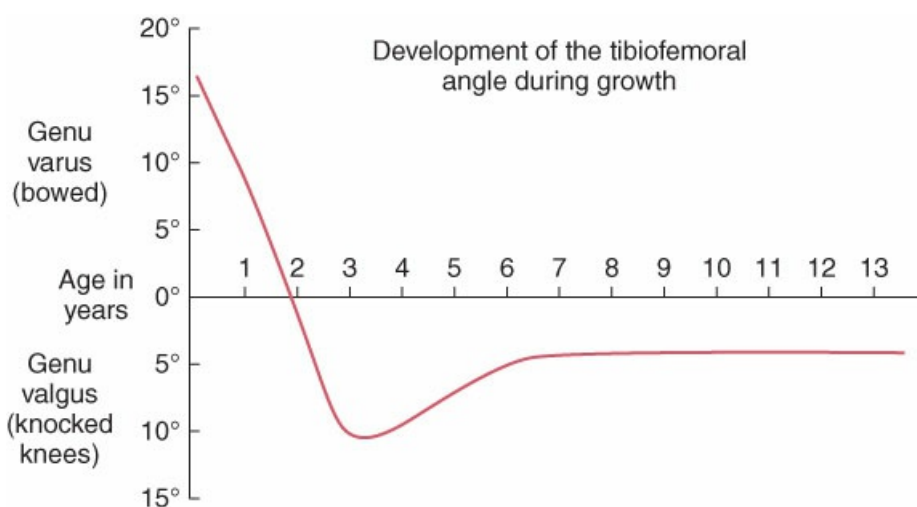

Figure 28-40 Changes in tibiofemoral alignment with growth shows that there is a natural progression from bowlegs at birth to physiologic knock-knees by the age of 3. (Modified from Kling T. Angular deformities of the lower limb in children. *Orthop Clin North Am.* 1987;18:514. Copyright © 1987 Elsevier.)

Pathologic conditions can cause knee bowing, including growth arrest of the medial tibial metaphysis, chondrodysplastic dwarfism, and vitamin D–resistant (hypophosphatemic or renal) rickets. These systemic conditions also cause deformities of other bones and joints. If bowlegs persist beyond 2 years of age, radiographic evaluation may be warranted.

FLAT FEET

Flat feet are another common skeletal variation. The most common type is the flexible flat foot. The longitudinal arch of the foot is absent or flat in stance, but reconstitutes when the foot is non-weight bearing. Most flexible flat feet are asymptomatic and result from ligamentous laxity affecting the many small joints of the midfoot. A flat foot that is rigid and has little passive motion may be caused by a congenital coalition of the tarsal bones. A flat foot associated with a tight heel cord may be caused by muscular dystrophy or cerebral palsy. High-arched feet (pes cavus) with clawed toes are the sequelae of peripheral neuropathies, such as hereditary motor and sensory neuropathy (formerly known as Charcot-Marie-Tooth disease).

DEVELOPMENTAL DYSPLASIA OF THE HIP

The incidence of developmental dysplasia of the hip, previously referred to as congenital dislocation of the hip, is 1.5 per 1,000 newborns. One-third of cases are bilateral. The condition shows a familial predisposition and is associated with intrauterine breech presentations. Girls are affected much more often than boys, possibly because their ligaments are more sensitive to the relaxing effects of maternal estrogen released in preparation for birth.

The early diagnosis of developmental dysplasia of the hip allows early treatment. All newborns and infants must be examined for hip instability. The diagnosis is never obvious, but must be sought by careful examination. Limited or asymmetrical thigh abduction suggests a hip abnormality (Figure 28-41). The infant's thigh is gently grasped by the long finger and thumb. With the hip and knee flexed 90°, the thigh is abducted, whereas the greater trochanter is gently pressed forward in an anterior direction. A palpable jump or click during this maneuver—Ortolani's sign—signifies that the femoral head has been reduced into the acetabulum and that the hip was dislocated. An opposite, provocation maneuver, in which adduction and posterior pressure is applied by the thumbs over the femoral head, will lever the hip out of the acetabulum (Barlow's sign) if the hip is unstable. These two tests are useful in the first 2 weeks of life when the child's ligaments are under the relaxing influence of maternal hormones. Treatment is most successful early in life and is accomplished by manipulative reduction (Ortolani's maneuver) and immobilization with the hips in a stable position of flexion and abduction using a Pavlik harness. If the hip remains dislocated, the acetabular socket does not develop normally and remains shallow.

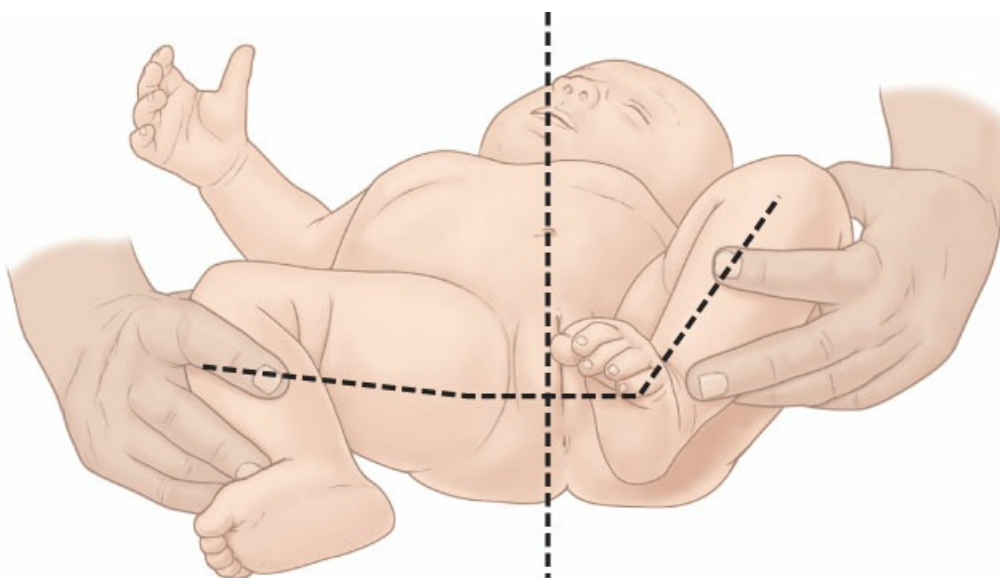

Figure 28-41 Limited hip abduction in congenital hip dislocation. The perineum should be perpendicular to the table. The limit of true hip joint motion is evidenced by concomitant movement of the perineum.

After 1 month of age, limited hip abduction is the most reliable sign of developmental dysplasia of the hip (Figure 28-41). Asymmetry of thigh and buttock folds or telescoping of the flexed femur are other signs of late hip dislocation. When the condition is bilateral, all physical signs that depend on noting asymmetry will be absent, making diagnosis more difficult. When the child begins walking, a short leg limp is evident when the hip dislocation is unilateral. A waddling, hyperlordotic gait is apparent if the condition is bilateral. Treatment after walking age is more difficult. Contracted hip muscles are gradually stretched with traction or an adductor muscle release. Operative hip reduction is likely needed, and the reduced hip must be maintained in a cast.

The head of the femur is cartilaginous until almost 9 months of age and is not visible on radiograph. (Radiographs are therefore of limited early diagnostic value.) Ultrasonography shows cartilage well and is useful in the first 9 months. Hip joint ultrasound can dynamically evaluate the hip under positional stress. After the femoral head ossifies, radiograph shows a dislocated hip to be displaced lateral and superior to a shallow acetabulum.

The management of developmental dysplasia of the hip requires prompt attention by an orthopedic specialist. When treatment is initiated early and followed closely, the prognosis for normal hip development and function is good.

LEGG-CALVÉ-PERTHES DISEASE

Legg-Calvé-Perthes is a condition of uncertain etiology that results in osteonecrosis of the femoral head in children 4 to 8 years of age. Boys are affected eight times more commonly than girls. Hip discomfort may be referred to the medial knee in the distribution of the obturator nerve. Therefore, pediatric patients complaining of knee pain should have their hip examined. The hip will display a subtle decrease in range of motion, especially in abduction and internal rotation. Hip abduction strength is also decreased and may cause a Trendelenburg limp, in which the child leans the torso over the affected hip.

Legg-Calvé-Perthes disease is self-limited and runs a 2- to 4-year course. Initial radiographs show minimal findings and may show disuse osteoporosis and hip joint space widening. Later, when the dead bone is being resorbed and revascularized, new bone is laid down on dead bone, causing the femoral head to appear dense (sclerotic). During this revascularization stage, radiographic changes are most dramatic. Pathologic fractures of dead trabeculae may occur with weight-bearing loads, causing a flattening of the femoral head. The femoral head may appear fragmented and laterally displaced. The metaphysis may be rarefied and broadened. A child with Legg-Calvé-Perthes disease should be referred to an orthopedic surgeon. Treatment consists of traction to regain motion followed by bracing or surgical osteotomy to keep the articular portion of the femoral head within the weight-bearing portion of the acetabulum. This may involve femoral or pelvic osteotomies.

SLIPPED CAPITAL FEMORAL EPIPHYSIS

A cause of limping in adolescence is a fracture of the proximal femoral growth plate or slipped capital femoral epiphysis. A slipped capital femoral epiphysis is more common in boys than girls, is bilateral in approximately 33% of cases, and usually occurs during the prepubescent growth spurt (i.e., 10 to 14 years of age). Two distinctly different body types are susceptible to the condition. One group consists of obese children with delayed gonadal development; the other includes very tall children who have grown rapidly.

In addition to a limp, patients may have pain localized to the knee or, less frequently, to the groin. The affected leg is held externally rotated. Internal hip rotation is limited and painful. An AP and Frog lateral pelvis radiograph is ordered to compare the painful hip to the other side. It is common for this condition to affect both hips. On AP radiographs, a line drawn tangential to the superior neck does not intersect the femoral head epiphysis as it does in a normal hip (Figure 28-42A). Displacement is more apparent on the lateral radiograph, in which the femoral head appears posteriorly on the femoral neck (Figure 28-42B). Untreated, this femoral head/neck slippage can continue until growth ceases. To prevent further displacement, the femoral head is fixed with multiple pins.

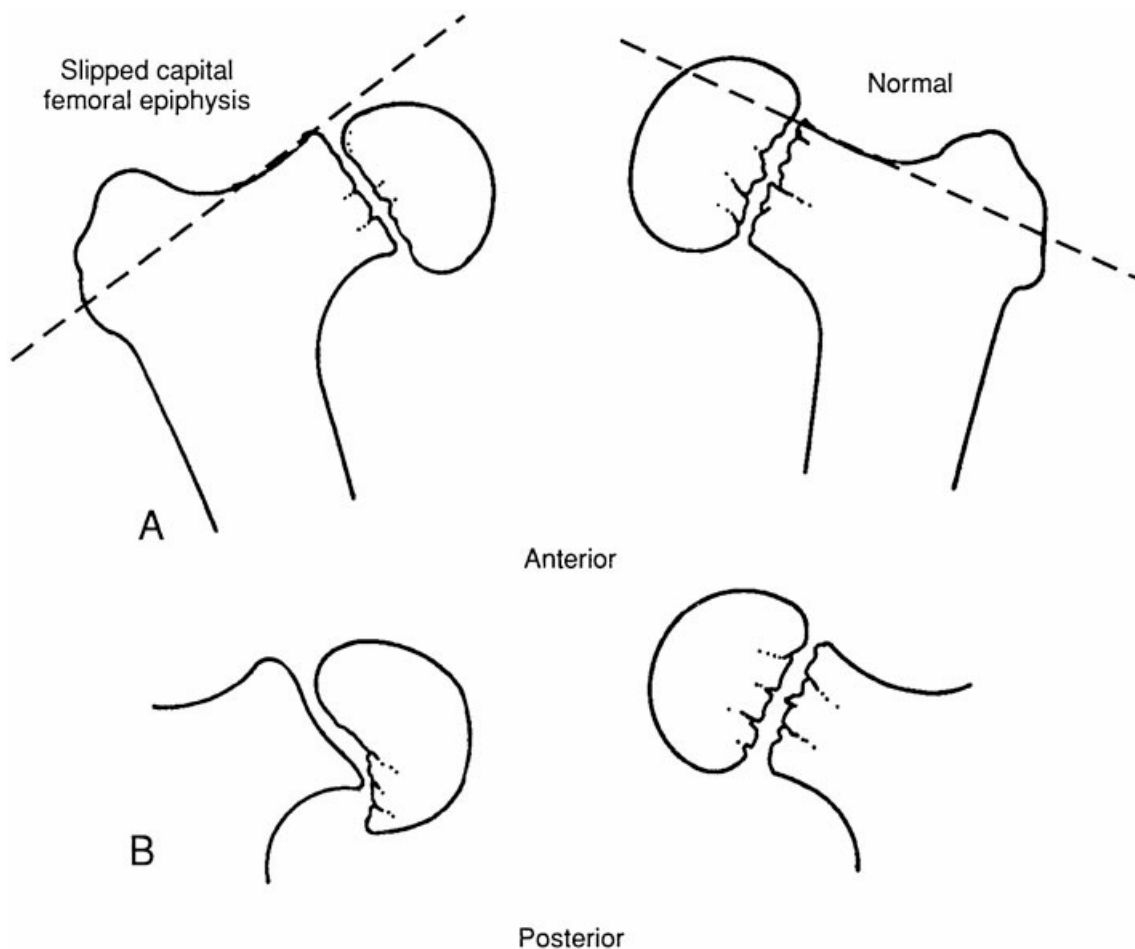

Figure 28-42 Slipped capital femoral epiphysis. The slipped capital femoral epiphysis on the left is compared to the normal hip on the right. **A**, On anterior–posterior radiograph, a line drawn tangential to the top of the femoral neck should pass through the normal femoral head (*right*). In a slipped femoral epiphysis, the line does not intersect the head but passes above it (*left*). **B**, On a lateral radiograph, the head of the femur has slipped posterior to the femoral neck (*left*). (From Lawrence PF. *Essentials of Surgical Specialties*. 3rd ed.

OSGOOD-SCHLATTER DISEASE

Osgood-Schlatter disease affects the insertion of the patellar tendon onto the tibial tubercle. It is believed to represent partial avulsion of the tibial tubercle in active children with avascular necrosis of the avulsed portion. The patient complains of pain over the tibial tubercle aggravated by kneeling, direct pressure, and running. The area is prominent and tender. Radiographs show irregular areas of bone deposition and resorption in the tibial tubercle. The condition is usually self-limiting and resolves as the growth plates close. Occasionally, a painful ununited nodule persists and is treated by excision.

CONGENITAL CLUB FOOT

The etiology of congenital club foot (**talipes equinovarus**) is unknown. It occurs in approximately 1:1,000 births and is twice as common in males as in females. Club feet are bilateral in 33% of cases. The condition is characterized by three deformities: the ankle or talus is plantar flexed (equinus), the hindfoot or calcaneus is inverted into varus, and the navicular bone and forefoot are shifted medially and supinated (metatarsus adductus; see Figure 28-39B). Untreated, this deformity causes the patient to walk on the lateral border of the foot, not upon the sole. The posterior muscles of the leg are atrophic and contracted. Neuromuscular abnormalities must be excluded in children with a club foot. Corrective casts are applied immediately with the gradual application of force directed to correct each of the three deformities. When a club foot is refractory to serial cast correction, surgical release of the tight soft tissue structures of the posteromedial foot and ankle is indicated.

SCOLIOSIS

Scoliosis is a curvature of the spine that is either flexible (correctable) or fixed (structural). A mobile form of scoliosis may be due to poor posture, the muscle spasm secondary to a prolapsed disk, or as compensation for a shortened leg. A fixed, structural scoliosis is accompanied by a rotational vertebral deformity that is not correctable by a change in posture. Scoliosis causes an asymmetry of the rib cage that is most noticeable when the patient bends forward. In stance, if the trunk is laterally shifted and not centered over the pelvis, the scoliotic curve is said to be decompensated. Decompensated scoliosis may be associated with a higher incidence of back pain.

Structural scoliosis can be caused by congenital vertebral deformities, neuromuscular diseases (e.g., myelomeningocele, cerebral palsy), or neurofibromatosis. Congenital scoliosis is due to abnormalities of vertebral formation. It is manifested at a young age and is rapidly progressive. These children frequently have associated neural tube, genitourinary, and cardiovascular malformations that occur at the same stage of embryologic development. A comprehensive assessment of these organ systems is mandated in the child in whom congenital scoliosis is identified. Neuromuscular scoliotic curves usually involve the full length of the spine. These curves result from paraspinal muscle imbalance produced by diseases such as polio, spinal muscle atrophy, cerebral palsy, and the muscular dystrophies. The scoliosis of neurofibromatosis is characterized by a short but severe curve.

The most common cause of scoliosis is idiopathic. It causes a painless progressive deformity of the thoracolumbar spine during adolescence. Girls are affected nine times more frequently than boys. The spinal deformity begins before puberty but increases most rapidly during the adolescent growth spurt. As the scoliotic curvature increases, the shape of the vertebrae and the attached ribs change. The vertebral bodies become wedge shaped, and the ribs prominent on the convex side of the curve. These changes of vertebral structure explain why the curves become inflexible over time. Aside from cosmetic concerns, severe thoracic spinal curves can compromise cardiopulmonary function. Some patients with large curves also develop degenerative spinal joint pain. Curve progression is more likely in young patients with larger curves. The goal of treatment is to prevent the scoliotic curve from increasing in magnitude. Spinal braces work well in smaller curves but must be worn until the cessation of growth. Larger curves or scoliosis that occurs with congenital or neuromuscular conditions that progress rapidly in severity despite bracing are managed with surgical correction and spinal fusion.

INFECTIOUS DISEASES OF THE MUSCULOSKELETAL SYSTEM

Musculoskeletal infection involves either bone (osteomyelitis), joints (septic arthritis), or soft tissues. Gram-positive organisms, primarily staphylococci, are usually the causative microbes. Gram-negative organisms have been increasing as a cause, especially in compromised hosts and in the nosocomial environment.

OSTEOMYELITIS

Bacteria may infect bone by one of the following four mechanisms:

1. Hematogenous spread from a distant site
2. Contamination from an open fracture
3. After an operative procedure on bone
4. Extension from a contiguous infected foci

Acute Hematogenous Osteomyelitis

Acute osteomyelitis occurs most commonly in children and is due to hematogenous spread from a distant site of infection. In the 0- to 3-month age-group, the common causative organisms are coliforms from the maternal birth canal to which the infant is exposed during delivery. *Haemophilus influenzae* from otitis media and pharyngeal sources is common until age 3. *Staphylococcus aureus*, which predominates in skin infections, is common in all age-groups.

Pathology

In children, metaphyseal capillaries turn back toward the diaphysis at the level of the growth plate, forming a turbulent area where organisms may be deposited. Because of this peculiarity of intraosseous vascular anatomy, the metaphyses of long bones are the most common foci of acute hematogenous osteomyelitis. Metaphyseal vessels cross the epiphyseal plate during a brief period of neonatal development, which permits epiphyseal infection to occur in infancy.

As trapped bacteria multiply and pus forms in metaphyseal tissue, the pressure within the unyielding bone causes intense pain, forcing the infection through the thin metaphyseal cortex to elevate and spread beneath the periosteum as a subperiosteal abscess (Figure 28-43). Periosteal stripping stimulates new bone formation that is seen on radiographs. The infection may envelop the bone or burst through the periosteum into the soft tissues.

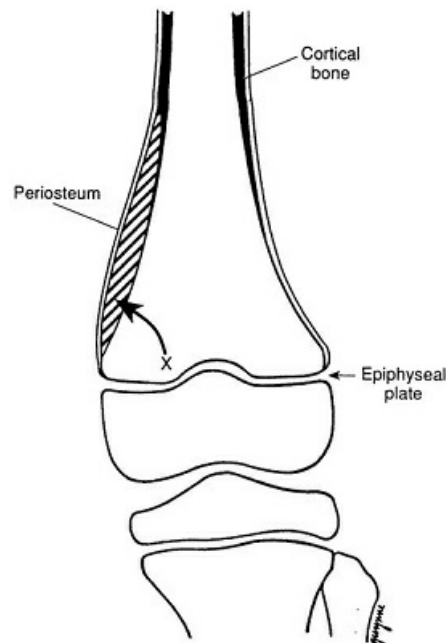

Figure 28-43 Osteomyelitis begins in the bony metaphysis, where hematogenous spread leaves bacteria entrapped in the end arteriolar system of interosseous blood vessels. With exponential bacterial reproduction, pressure within the unyielding bone causes pain and forces the infection through the thin metaphyseal cortex to form a subperiosteal abscess. The epiphyseal plate and periosteum provide a temporary barrier to the infection. *X*, infected foci; *arrow*, path of infection; *shaded area*, periosteum stripped from bone. (Modified with permission from Salter RB. *Textbook of Disorders and Injuries of the Musculoskeletal System*. 3rd ed. Baltimore, MD: Lippincott Williams & Wilkins; 1999.)

Clinical Presentation

The onset is acute, and progression can be rapid, even life threatening. The child experiences severe pain near the end of a long bone and guards the limb, unwilling to move it. With septicemia, there may be fever, increased irritability, or malaise. Soft tissue swelling occurs late and indicates that the infection has spread beyond the bone. The white blood cell (WBC) count and erythrocyte sedimentation rate are usually elevated. Radiographic changes occur late and may not provide evidence of infection for 1 week or more. A three-phase technetium pyrophosphate bone scan can distinguish among soft tissue cellulitis, rheumatic fever, and acute hematogenous osteomyelitis earlier in its clinical course.

Evaluation and Treatment

Blood cultures should be obtained along with a bone marrow aspirate for cultures and Gram stain. Parenteral antibiotic treatment should be initiated to cover organisms common to the child's age-group, and final antibiotic selection will depend on the results of bacteriologic cultures and sensitivities. If local and systemic

manifestations of the infection have not improved within 24 hours, open surgical drainage of subperiosteal pus is indicated, as is bone drilling. Antibiotic therapy should be continued for at least 3 weeks to fully eradicate the organism. Serial sedimentation rates are useful in monitoring the therapeutic response: elevated rates should return to normal values as the infection resolves. Late complications of hematogenous osteomyelitis include the development of persistent or recurrent chronic osteomyelitis, pathologic fractures, and growth disturbances from epiphyseal plate injury.

Adult osteomyelitis typically occurs after an open fracture or as a complication of surgery. Proper management of open fractures with aggressive and repeated debridement of devitalized tissue, wound irrigation, appropriate antibiotic coverage, fracture stabilization, and delayed wound closure serve to decrease the incidence of posttraumatic infection. A clean operative environment (e.g., room, air, personnel), nontraumatic tissue handling, adequate hemostasis, and prophylactic antibiotic administration—especially in implant surgery—are surgical methods that prevent postoperative infections. Effective treatment of an infected implant requires surgical removal of the implant, debridement, and parenteral antibiotics. *S. aureus* remains the leading cause of bone infection in adults. Some infections can result from less virulent organisms such as *Staphylococcus epidermidis*. Diabetic foot infections tend to be due to mixed aerobic and anaerobic bacteria.

Chronic Osteomyelitis

The incomplete eradication of a previous bone infection results in chronic osteomyelitis. Bacteria that have been protected from leukocytes and antibiotics by a surrounding wall of avascular dead bone (sequestrum) remain dormant in the dead bone. Many years after the initial infection, the bacteria can suddenly multiply, form a sinus, and drain, or they can cause an acute recurrence of the osteomyelitis. Infected, sequestered bone needs to be surgically debrided (saucerized). Soft tissue coverage may be required to enhance local blood supply and antibiotic delivery. A bone graft or bone transport (distraction osteogenesis) may be necessary if radical amounts of infected bone have been resected.

SEPTIC ARTHRITIS

Pathology

When bacteria invade a synovial joint, the inflammatory process can cause rapid, severe destruction of the articular cartilage. In children, septic arthritis occurs as an extension of hematogenous osteomyelitis. The joints commonly involved are those in which the metaphysis resides within the joint capsule: the hip, elbow, and shoulder. Because the metaphysis is enclosed in the joint capsule, what begins as osteomyelitis can erupt through the cortex to involve the joint in the septic process (Figure 28-44). Thus, in children, the causative organisms of septic arthritis are the same as those involved with osteomyelitis. *Staphylococcus* predominates in all age-groups. Gram-negative organisms affect children younger than 3 years. In adults, joint infections occur via hematogenous spread, after penetrating wounds, and rarely as a manifestation of disseminated gonorrhea.

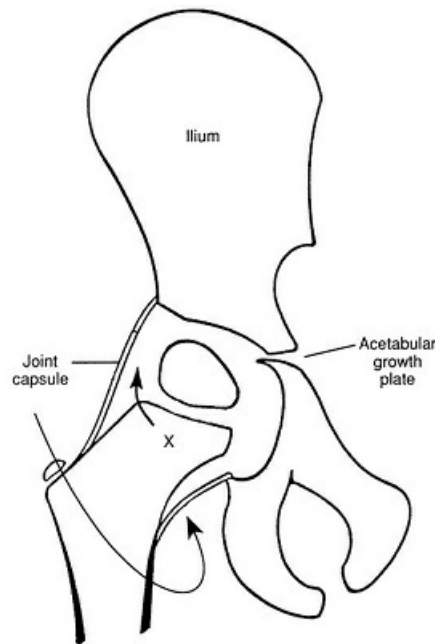

Figure 28-44 In children, septic arthritis occurs as a consequence of hematogenous osteomyelitis. The joints involved are those in which the bony metaphysis resides within a joint capsule, such as the hip. When osteomyelitis erupts through the metaphyseal cortex, it will infect the joint space. X, infected foci; arrow, path of infection. (Modified with permission from Salter RB. *Textbook of Disorders and Injuries of the Musculoskeletal System*. 3rd ed. Baltimore, MD: Lippincott Williams & Wilkins; 1999.)

Evaluation

If a newborn is profoundly ill and unresponsive, the diagnosis of septic arthritis may be difficult to establish. The major finding on physical examination is restricted, painful joint motion. The joint is also tender to palpation. Early radiographs and peripheral WBC counts are usually nonspecific. Because treatment delay has dire consequences, the clinical suspicion of a septic arthritis is enough to warrant emergency joint fluid aspiration for cell count, culture, and Gram stain. To document that the joint has been entered, an arthrogram should be performed after aspiration. Joint aspiration through an area of cellulitis is contraindicated, because it may introduce organisms into the joint.

In the patient with active inflammatory arthritides on suppressive medications, acute septic arthritis can be mistaken for an acute flare of inflammatory arthritis. Joint aspiration for cell count, crystal evaluation, and Gram stain and culture should be performed to rule out infection. A WBC count <50,000 is typically noninfectious, whereas >100,000 is infectious. However, a WBC count in the 50,000 to 100,000 range can be either inflammatory or infectious. Once an aspirate of the joint is performed, the patient should be treated with antibiotics pending results of the cell count and Gram stain.

Treatment

To prevent the rapid degradation of articular cartilage by pyogenic toxins, treatment of a septic joint is an emergency. The most effective treatment is surgical incision of the joint capsule (arthrotomy), drainage, debridement of infected tissue, and joint irrigation. Intravenous antibiotic therapy is started, and the wound is loosely closed over a drain. In the knee, arthroscopic drainage, irrigation, and synovectomy have proven

equally effective in the treatment of joint sepsis. The potential complications from septic arthritis include arthritis, epiphyseal necrosis, pathologic joint dislocation, growth disturbances, leg length discrepancies, and limb deformity.

INFECTED HAND FLEXOR TENOSYNOVITIS

Improperly treated hand infections can cause severe disability. A flexor tendon sheath infection is especially serious because it can rapidly destroy the tendon's gliding mechanisms, create adhesions, and cause severe loss of joint motion. Tendon sheath infection can even cause tendon necrosis.

The prevailing infecting organism is *S. aureus*. Pyogenic flexor tenosynovitis is commonly caused by a penetrating palmar injury but can also occur by means of hematogenous seeding.

Kanavel described the four classic physical signs of infected flexor tendon sheaths as follows:

1. The entire digit is enlarged and swollen (looks like a sausage).
2. The finger is held in a flexed posture.
3. There is tenderness over and limited to the course of the tendon sheath (tender with anterior–posterior pressure but not medial–lateral pressure).
4. There is exquisite pain with passive digital extension.

Pyogenic hand infections are limb threatening and require emergency care. If treated early with parenteral high-dose antibiotic therapy, the infectious process may be halted. Failure of symptoms and signs to improve over 24 to 48 hours warrants surgical drainage with irrigation. Early active range-of-motion exercise is needed to rehabilitate hand function.

NECROTIZING FASCIITIS

Necrotizing fasciitis (“flesh-eating bacteria”) is a rare but potentially deadly soft tissue infection of the fascia that occurs most commonly in an immunocompromised host (e.g., diabetics). Its diagnosis may be complicated by the fact that it can mimic cellulitis or compartment syndrome, and it is rapidly progressive and usually requires emergent diagnosis and treatment. Typically, necrotizing fasciitis develops after a wound has occurred, most commonly the foot, but it can begin without a break in the skin.

There are three types of necrotizing fasciitis. Type one is polymicrobial, which is most common in the immunocompromised person. Type two is the classic group A β -hemolytic *Streptococcus* with or without *S. aureus* and usually seen in previously healthy patients. Type three is caused by marine bacteria.

The early clinical presentation involves swelling, erythema, and pain out of proportion to the appearance of the limb. These may rapidly progress to bullae, necrosis of skin and underlying soft tissues, and subcutaneous crepitus. As the infection spreads, signs and symptoms of systemic septic shock may develop. The Laboratory Risk Indicator for Necrotizing Fasciitis (LRINEC) score emphasizes the following abnormal laboratory values as a diagnostic aid: elevated WBC count, glucose, C-reactive protein, and creatinine and low sodium and hemoglobin.

Treatment consists of a combination of emergent wide surgical debridement and intravenous antibiotics. Necrosis of fascia and superficial soft tissues can result in gray, watery, foul-smelling “dishwater” pus, as seen

at the time of debridement. Time to surgical debridement is the most important factor for limb salvage and survival.

The diagnosis of necrotizing fasciitis should be considered for any individual who has unexplained limb pain and the above abnormal laboratory values. Because of its fulminant course, loss of limb and life are not uncommon, and even today mortality rates can approach 25%.

INFLAMMATORY DISEASES OF THE MUSCULOSKELETAL SYSTEM

Arthritis means joint inflammation. The two common forms are **osteoarthritis** and **rheumatoid arthritis**. The management of arthritis as it affects specific joints is well described in orthopedic and rheumatology texts. In this section, treatment will be discussed in general terms.

OSTEOARTHRISIS

Osteoarthritis, also called degenerative joint disease, is the most prevalent form of arthritis affecting adults and is characterized by the progressive narrowing of articular cartilage, sclerosis in the subchondral regions, and a hypertrophic response of bone and cartilage (osteophyte formation). In the adult population older than 65 years, there will be radiographic evidence of joint degeneration affecting one or more joints. Its incidence increases with age and has no sex predilection. The etiology of osteoarthritis is not clearly understood; however, mechanical joint stresses are related to its development, and arthrosis results from joint surface incongruity, malalignment, and joint instability.

Pathology

Articular cartilage has physical properties that tolerate a limited amount of stress per unit surface area. When these forces are exceeded, the cartilage will show signs of wear. Pathologically, articular cartilage becomes softened, frayed, and eventually fibrillated. Focal cartilage erosions become widespread and expose the underlying subchondral bone. This bone becomes sclerotic and stiff as the trabeculae thicken and cysts form. At the periphery of the joint, spur-like bony outgrowths covered by hyaline cartilage (osteophytes) develop. Osteophytes are a biologic attempt to decrease joint stress by increasing joint surface area and decreasing motion.

The radiologic hallmarks of **osteoarthritis** are as follows (Figure 28-45):



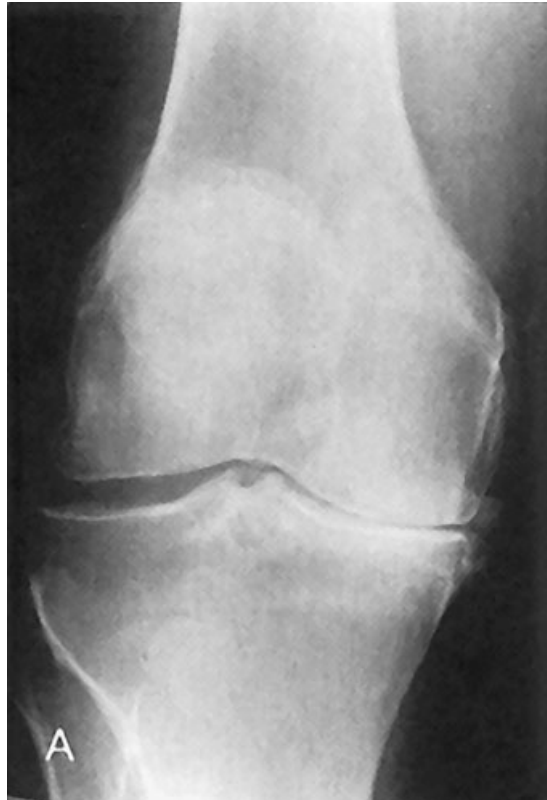

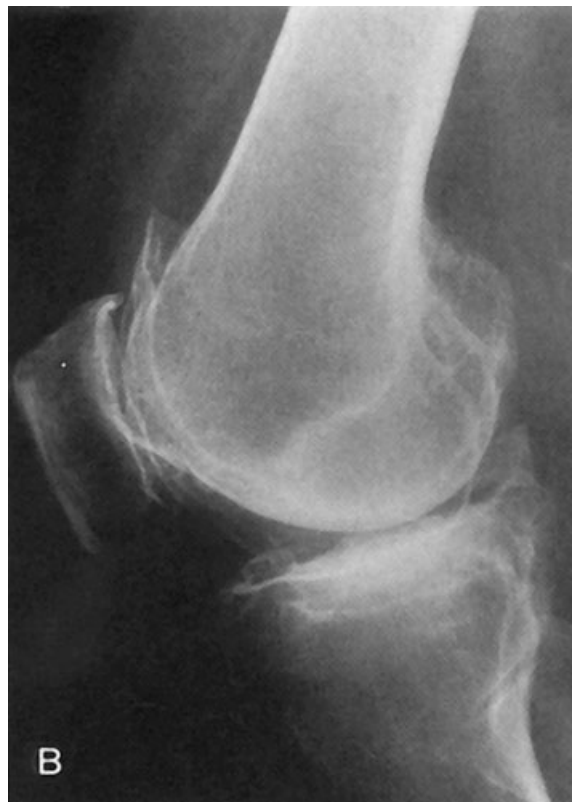

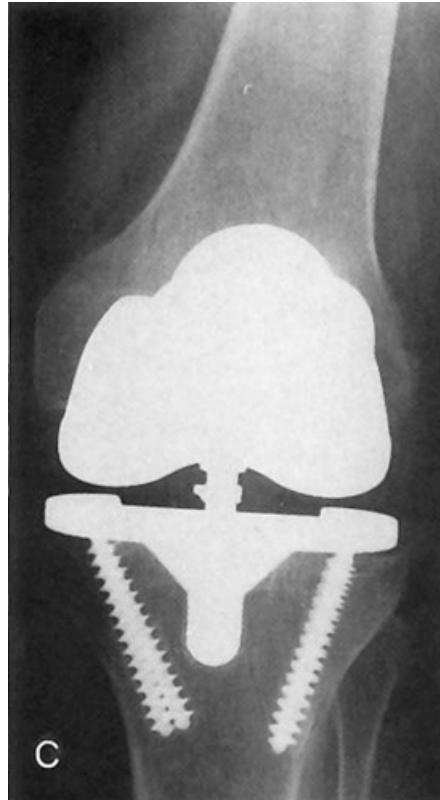

Figure 28-45 Osteoarthritis affecting the knee joint. A, The anterior–posterior radiograph shows joint space narrowing, subchondral sclerosis, and a hypertrophic osteophytic response of the bone at the joint margins. B, Osteophytes (seen better on this lateral radiograph) decrease joint motion and increase joint surface area, in a biologic attempt to decrease excessive joint surface stresses. C, The knee ultimately required total joint replacement. (From Lawrence PF. *Essentials of Surgical Specialties*. 3rd ed. Philadelphia, PA: Lippincott Williams & Wilkins; 2007.)

1. Localized joint space narrowing
2. Subchondral bone sclerosis
3. Osteophytes
4. Subchondral cysts

Symptoms of degenerative joint disease begin gradually with joint pain brought on by activity and relieved by rest. The patient may report a history of joint swelling, stiffness, and the slow, progressive loss of joint motion. Because the articular cartilage has no nerve supply, the pain of osteoarthritis is believed to originate in the periarticular structures. Pain and crepitus (a grinding sensation) occur with joint motion, and signs and symptoms often correlate with the degree and extent of radiographic abnormalities. It must be emphasized that osteoarthritis is generally a local disease. Multiple joint involvement suggests a systemic process (inflammatory arthritis).

While weight-bearing joints (e.g., hip and knee) are most frequently involved, degenerative joint disease may also occur in the hand or in the great toe at the MTP joint. If present in the hand, it commonly affects the trapeziometacarpal joint in the thumb, and pain occurs at the base of the thumb with pinching.

Treatment

Nonsurgical Treatment

The goal of nonsurgical treatment of osteoarthritis is to relieve pain and maintain strength and function. Reduction of joint load by means of activity modifications, weight loss, or walking aids (e.g., a cane) may provide some relief from symptoms. Physical therapy alleviates pain with the use of heat while attempting to maintain joint motion and muscle strength through exercise. Medications for osteoarthritis may include nonsteroidal anti-inflammatory drugs, simple analgesics, dietary supplements, or intra-articular injection of steroids or lubricating agents. Nonsteroidal anti-inflammatory drugs that interfere with the pain-producing products of inflammation (e.g., prostaglandins, lymphokines, kinins) can reduce pain and swelling. These drugs can have adverse effects, including rashes, peptic ulceration, and tinnitus. Simple analgesics (e.g., acetaminophen) have been shown to be efficacious in the management of musculoskeletal pain; however, the chronic use of narcotics is to be avoided. Intra-articular steroid injections provide dramatic relief of acute arthritic symptoms. However, the repeated use of steroids may accelerate joint deterioration by deleterious effects on the metabolism of the cartilage. The injection of intra-articular lubricating agents (hyaluronic acid) may provide short-term symptomatic relief of arthritis. There are numerous dietary supplements (e.g., glucosamine and chondroitin sulfate) whose benefits in the management of degenerative joint disease have been claimed but have yet to be substantiated in scientific studies. The role of platelet-enriched plasma on the course of arthritis is not clear at this time.

Surgical Treatment

The selection of surgical procedures depends on the stage, site, and debility caused by the arthrosis. There are four categories of bony procedures: osteotomy for joint realignment, partial joint replacement, total joint replacement, and joint fusion (or arthrodesis). An osteotomy realigns the extremity, corrects deformity, and shifts weight-bearing forces from worn joint surfaces to healthier cartilage. This procedure should be considered in younger patients with degenerative arthrosis of the knee. An example would be a valgus-producing tibial osteotomy for a varus knee with symptomatic medial compartment arthrosis.

Partial joint replacement uses prosthetic components to resurface either the medial, lateral, or patellofemoral compartments of the knee. These devices are used in the presence of single compartment disease with intact cruciate ligaments and functional range of motion. Total joint arthroplasty (Figure 28-45C) involves the replacement of articulating surfaces with low-friction, metal, and high-molecular-weight polyethylene surfaces. Total joint arthroplasty is an extremely successful procedure that profoundly relieves pain in more than 90% of cases. Joint replacement is not without complications: prosthetic components wear out, loosen, become infected, and cause local osteoporosis and periprosthetic fractures. Therefore, joint replacement is reserved for patients with advanced **arthrosis** and a relatively sedentary lifestyle.

Joint arthrodesis is an effective procedure that converts painful arthritic joint motion into a painless, stable, stiff joint. Arthrodesis is a durable procedure that is indicated in young, very active patients with isolated joint involvement (e.g., great toe, spine, ankle). Large joint arthrodesis is contraindicated in patients with systemic multiple joint inflammatory arthritis.

RHEUMATOID ARTHRITIS

Rheumatoid arthritis is an inflammatory disorder of unknown etiology. It is a chronic symmetrical polyarthritis with a relapsing course that frequently leads to progressive joint destruction, deformity, and incapacitation. The disease occurs in women more commonly than men (3:1 predominance) and has a genetic basis with individuals with the HLA-DR4 haplotype having a risk of developing the disease. Regardless of the inciting factor, the immune system is involved in the disease process; 80% of patients have autoantibodies to the Fc region of immunoglobulin G (IgG), and the immunoglobulin M (IgM) autoantibody is termed the rheumatoid factor. Although the presence of the rheumatoid factor is not diagnostic of the disorder (1% to 5% of normal subjects have it), high titers are associated with severe joint disease, multisystem involvement, and a poor prognosis.

Pathology

The pathology of rheumatoid arthritis results from synovial inflammation of joints and tendon sheaths. As the synovial membrane becomes infiltrated by macrophages and lymphocytes, it undergoes hypertrophy and causes joint swelling and effusions. The byproducts of the inflammatory process injure adjacent bone and cartilage. Hypertrophic synovial cells proliferate, forming a “pannus,” and damage the articular cartilage. Recurrent joint swelling stretches the capsule and supportive ligaments, which causes joint instability, deformity, and further mechanical injury. Adjacent inflammatory processes weaken tendons and cause muscle imbalance in the complex joint systems of the hand. Joint and tendon subluxation is common in rheumatoid hands that become weak and deformed (Figure 28-46). The systemic nature of the disease is made evident by its extra-articular manifestations, which include vasculitis, neuropathy, iritis, lymphadenopathy, splenomegaly, and polyserositis.



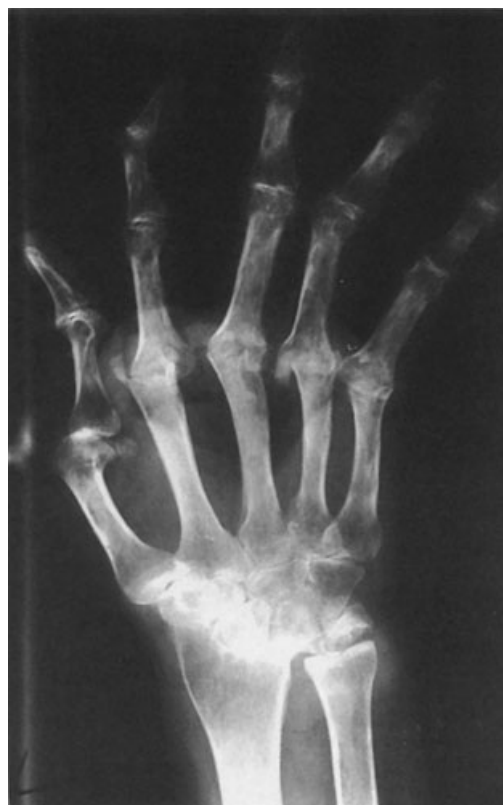

Figure 28-46 Radiographic evidence of rheumatoid arthritic joint involvement, with soft tissue swelling and multiple metacarpophalangeal joint palmar dislocations. Disuse osteoporosis is evident. Actual cartilage destruction causes joint space narrowing, as exemplified at the proximal interphalangeal and wrist joints. Bone erosions occur at the site of synovial attachments. Osteophytic changes of bone hypertrophy typical of osteoarthritis are unusual with rheumatic diseases. (From Lawrence PF. *Essentials of Surgical Specialties*. 3rd ed. Philadelphia, PA: Lippincott Williams & Wilkins; 2007.)

Just as the pathophysiology of rheumatoid arthritis differs from that of osteoarthritis, so do the radiologic features. Soft tissue swelling and periarticular osteoporosis are the early signs of rheumatoid arthritis. Diffuse cartilage destruction leads to generalized joint space narrowing and bone erosions at the site of synovial attachments (Figure 28-46). Joint deformity, cystic bone destruction, and joint ankylosis mark end-stage disease. Hypertrophic osteophytes are rare in rheumatoid arthritis.

Treatment

The treatment of rheumatoid arthritis is directed toward pain relief, suppression of the inflammatory synovitis, prevention of joint deformities, and early joint reconstruction. In its early stages, the synovitis is inhibited by drug therapy or managed by surgical removal of the diseased synovium (synovectomy). Splinting the involved joints in functional positions during acute flare-ups rests the joint, prevents contractures, and minimizes deformity. Exercises to maintain range of motion and muscle strength—although painful and frustrating to the patient—are encouraged. With advanced joint destruction, tendon ruptures are repaired, and excisional or replacement arthroplasty helps to restore mobility and function.

To optimize the patient's function, it is often necessary to use mechanical aids and adaptive apparatus and to modify the physical layout of both the home and the workplace. The proper management of rheumatoid arthritis requires the multidisciplinary teamwork of a rheumatologist, surgeon, physiotherapist, occupational therapist, and social worker.

More recently, anti-tumor necrosis factor (anti-TNF) preparations have been added to the treatment of patients with systemic inflammatory arthritis. There are reports of dramatic reduction in pain for some patients. The effects of long-term use of drugs of this class are not known.

OTHER ARTHRITIDES

Although osteoarthritis and rheumatoid arthritis are the most common arthritic conditions, there are a myriad of other arthritic diseases, including infections, gout, chronic juvenile arthritis, the spondyloarthropathies of ankylosing spondylitis, Reiter's disease, and psoriatic arthritis. Additionally, neuropathies, hemophilia, and many other diseases may have arthritic manifestations. Complete medical histories and review of system are thus crucial in determining the underlying etiology of a patient's joint pain.

Some arthritides, such as gonococcal arthritis and Lyme disease, are caused by infectious agents. Systemic gonococcal infection may be associated with petechial and pustular rashes on the palms and soles of the feet, and joint aspiration and culture reveal typical Gram-negative diplococci. Infection usually involves small joints, especially of the hands and feet. Treatment with cefuroxime 1 g intravenously daily for 7 days or penicillin 10 to 20 million units daily for 7 days, if sensitive, usually leads to full recovery, because the

organism does not produce collagenase.

Lyme disease is caused by the spirochete *Borrelia burgdorferi*. The infective agent is carried by ticks that live on deer. The clinical course tends to be a migratory polyarthralgia with or without a rash. The symptoms usually subside after antibiotic treatment with doxycycline 100 mg PO bid or amoxicillin 500 mg PO q6h for 10 days.

With gouty arthritis, microscopic analysis of joint fluid under polarized light reveals splinter-like, monoclinic, negatively birefringent uric acid crystals, whereas in pseudogout, positively birefringent, rhomboid-shaped, calcium pyrophosphate dihydrate crystals are apparent. Radiographs of the latter may show typical articular cartilage or meniscal calcification. Acute flares of crystal-induced arthritis are treated with high doses of nonsteroidal anti-inflammatory drugs or colchicine. Long-term preventive treatment of gout involves use of allopurinol to decrease systemic uric acid levels.

BONE NECROSIS

Interruption of the blood supply to bone results in bone cell death (osteonecrosis or avascular necrosis). Traumatic causes of osteonecrosis have been discussed and involve vascular injury or interruption of the blood supply to bones. The femoral head, talus, carpal lunate, and scaphoid are prone to avascular necrosis. These bones are all extensively covered by articular cartilage and have limited soft tissue attachments. Legg-Calvé-Perthes disease of the femoral head represents a form of avascular necrosis in developing skeleton. Nontraumatic causes of osteonecrosis involve intraosseous microvascular disturbances that result from either arterial emboli or impairment of venous outflow. Either of these mechanisms can compromise bone perfusion.

Patients on glucocorticoid therapy (especially those with systemic lupus erythematosus and/or those who have had a renal transplant) are at higher risk for developing osteonecrosis. The thrombi of hemoglobinopathies (e.g., sickle cell disease), the nitrogen bubbles of decompression sickness (dysbarism), the glucocerebroside deposits of Gaucher's disease, hyperuricemic crystals, fat emboli of alcoholism, and pancreatitis may cause an occlusive form of bone infarction. Affected bones have a paucity of arterial anastomoses. The femoral head of the hip is the most frequently affected by avascular necrosis.

PATHOLOGY

Bone is a living tissue that is in a dynamic state of homeostasis involving bone resorption, replacement, and remodeling. Unlike other tissues, normal bone turnover occurs slowly. Following a loss of blood supply, bone cell and marrow necrosis occur within 24 hours. Although these changes can be detected microscopically by the absence of osteocytes from their lacunae, there is often a delay of as much as 5 years between the onset of symptoms and the appearance of radiologic abnormalities. MRI is the most sensitive method of detecting early osteonecrosis.

The revascularization process is slow. The living bone surrounding the infarction becomes hypervascular. The hyperemia of the surrounding bone causes local bone mineral resorption appearing as osteopenia on x-ray. Dead tissue retains its density and appears white (sclerotic) on x-ray. As vessels invade and try to repair the necrotic zone, new bone is laid down on the old trabeculae, and dead bone is removed by osteoclasts. This reparative process weakens the femoral head at the margins of the infarct. With persistent weight-bearing

stress, the necrotic subchondral bone may fracture, leading to severe pain and rapid joint degeneration (Figure 28-47). Initially, the articular cartilage remains intact because it is nourished by synovial fluid. When a subchondral fracture occurs, the bone support is lost. The articular cartilage becomes separated from the subchondral bone, and a process similar to osteoarthritis causes joint destruction.



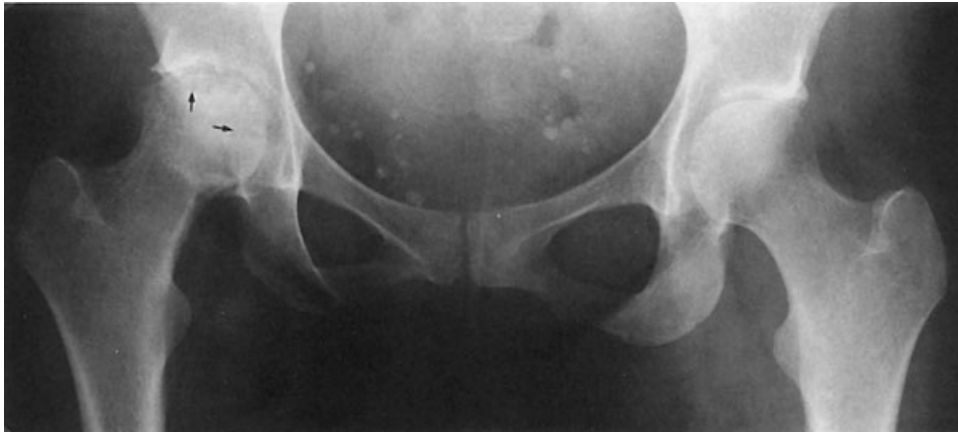

Figure 28-47 Advanced avascular necrosis of the femoral head in a patient with sarcoidosis who had been treated with systemic steroids. The femoral head is dense (sclerotic). There is evidence of a subchondral lucency (arrows) with joint surface flattening, collapse, and marginal osteophyte formation. (From Lawrence PF. *Essentials of Surgical Specialties*. 3rd ed. Philadelphia, PA: Lippincott Williams & Wilkins; 2007.)

EVALUATION AND TREATMENT

The symptoms of osteonecrosis may not become manifest until a subchondral fracture occurs. Symptoms begin with painful limited active motion. Two-thirds of patients complain of pain at rest, which can occur at night. In the elderly, spontaneous osteonecrosis of the femoral condyle occurs with the sudden onset of severe knee pain not associated with trauma. Many cases show increased bone scan activity over the femoral condyle adjacent to the necrotic zone.

The prevention of joint loading until natural healing processes are completed on the basis of conservative treatment. Core decompression, in which a hole is drilled through the dead cancellous bone, may be of benefit. Intraosseous pressure is decreased as the biopsy tract creates an avenue for revascularization.

Although the inciting agent is vascular, the joint deterioration results from loss of mechanical support for the articular surface. The management principles for advanced disease are similar to those employed in the treatment of osteoarthritis. If the volume of dead bone is large, total joint replacement is a reasonable treatment option. Unfortunately, avascular necrosis occurs in younger patients, whose high activity levels place stresses that can exceed the design tolerance of implants.

DEGENERATIVE DISEASES OF THE SPINE

LUMBAR SPINE

Low back pain is the most common musculoskeletal complaint for the 30- to 65-year age-group. Eighty percent (80%) of adults experience an episode of low back pain severe enough to interfere with normal daily

activities. In the United States, the annual cost of back-related medical payments is estimated at \$16 billion. An additional \$50 billion is attributed each year to lost worker productivity.

Anatomy and Physiology

Degenerative joint disease is far more common to the joints of the spine than to the joints of the limbs. The spine is an articulated column of vertebrae that protects the spinal cord and nerve roots. The neural elements also can be affected by degenerative spinal pathology. The motion segment of the spine is composed of two bony vertebrae covered with cartilage end plates and the intervertebral disk. Vertebral motion takes place through a three-joint complex: the intervertebral disk and two posterior synovial facet joints (Figure 28-48A). The disk is composed of a central gelatinous nucleus pulposus and an elastic **annulus fibrosus** (Figure 28-48B). In flexion–extension and lateral bending, the vertebrae moving through the spatial orientation of the paired facet joints direct spinal motion. The lumbar vertebral facets are in the sagittal plane and permit flexion and extension. The thoracic facets are oriented in more of a horizontal plane, allowing lateral bending and rotatory motion. Degenerative spine disease anatomically affects the two sites of spinal motion—the disk and/or the facet joints. The ligaments that tether the vertebrae together include the anterior and posterior longitudinal ligaments attached to the vertebral bodies. The ligamentum flavum connects the laminae with the interspinous and supraspinous ligaments between the spinous processes (Figure 28-49). The paraspinal muscles are complex and span two to five vertebral segments. These muscles power spinal motion and help absorb the stresses of erect bipedal posture.

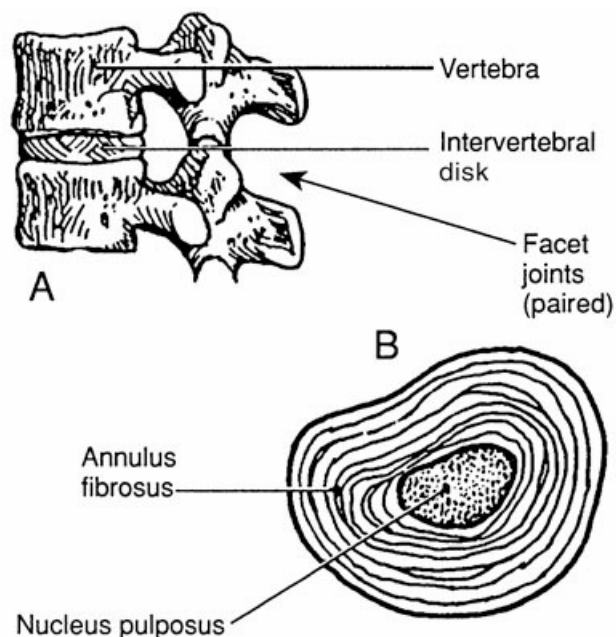

Figure 28-48 A, The spinal motion segment consists of two vertebral bodies and the intervening disk. Motion occurs through two paired facet joints and the disk. The vertebrae rock or pivot over the disk in flexion and lateral bending. B, The disk comprises a central gelatinous nucleus pulposus and its peripheral fibrous encasement, the annulus fibrosus. (Reprinted with permission from American Academy of Orthopaedic Surgeons. *Athletic Training and Sports Medicine*. 2nd ed. Rosemont, IL: American Academy of Orthopaedic Surgeons; 1991:515.)

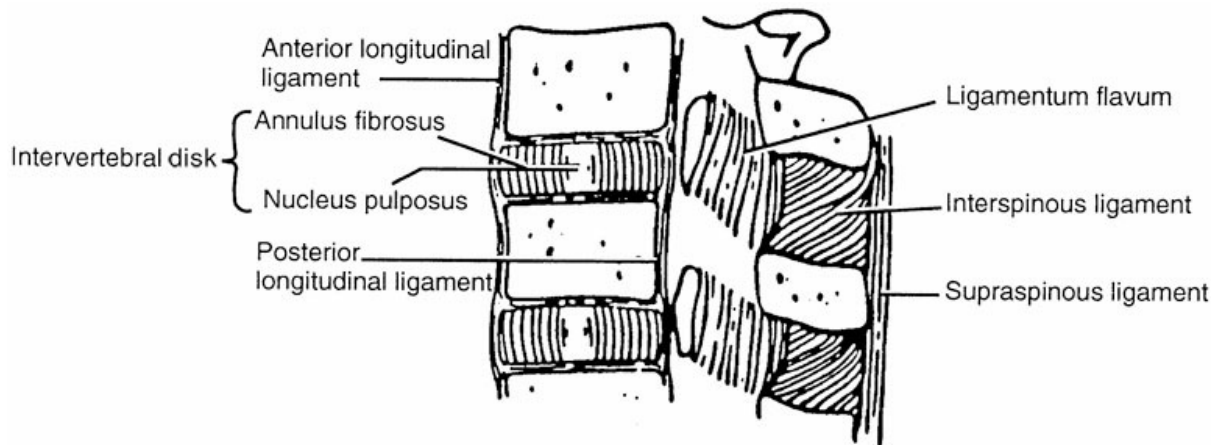

Figure 28-49 The ligaments of the spinal column. (Reprinted with permission from Wilson FC, ed. *The Musculoskeletal System: Basic Processes and Disorders*. 3rd ed. Philadelphia, PA: JB Lippincott; 1983.)

Etiology of Low Back Pain

Contrary to popular opinion, the vast majority of low back pain is not due to a “slipped disk.” In 80% to 90% of patients with low back pain, the pain is of unknown etiology and the pathology remains obscure. Fewer than 10% of patients experience pain in the sciatic nerve (L5–S3) distribution (“sciatica”). Only 1% to 2% of patients require surgical treatment for a disk herniation. With symptomatic care, 50% improve in 2 weeks and 90% in 3 months.

Pathophysiology

Lumbar Strain (Mechanical Back Pain)

Most cases of back pain result from minor events, not from significant trauma. Many injuries involve myofascial strains, minor ligament injury, or overuse. Lack of exercise, poor muscle tone, and obesity contribute to minor postural injuries of the spine. This type of mechanical back pain is common in women during or after pregnancy. The pain of mechanical strain rarely radiates beyond the knee and remains localized to the spine and buttocks. More than 80% of these back problems resolve within 6 weeks of onset.

Spondylolysis and Spondylolisthesis

The facet joints of the lumbar spine are oriented in the sagittal plane, which permits flexion and extension while resisting rotational and lateral bending motion. When the spine is hyperextended, the facet joints are engaged. If a rotational twisting force is added, the lamina may fracture, either after an acute injury or from the stress of repetitive microtrauma. The fracture occurs immediately caudal to the superior facet in a region called the pars interarticularis (Figure 28-50A). This injury, **spondylolysis**, occurs 10 times more often in gymnasts than in age-matched controls and may result from back extension during dismount landings.

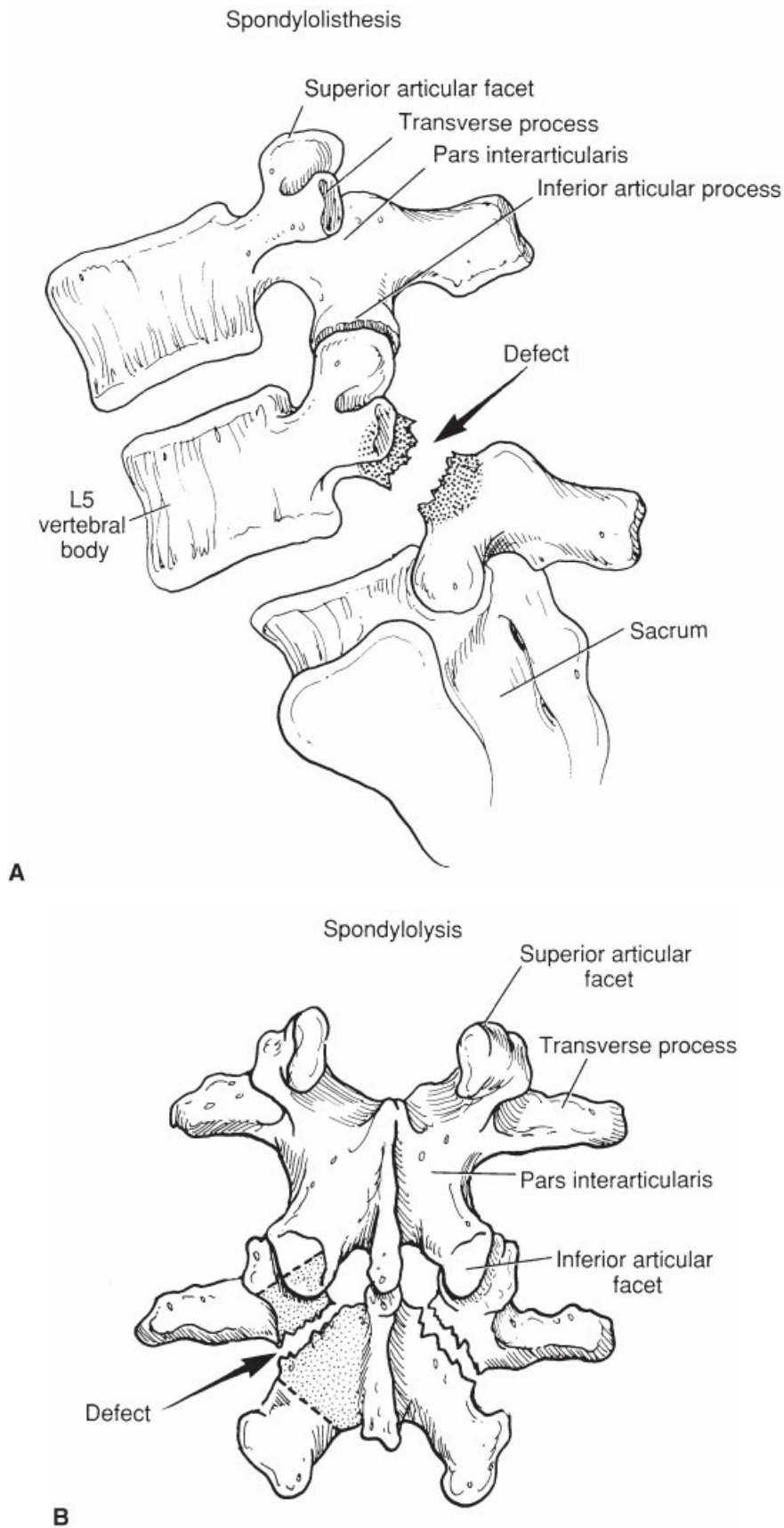

Figure 28-50 The lumbar facet joints are oriented in the sagittal plane and allow flexion and extension. With lumbar extension, the facet joints engage; when a significant rotatory force is added, the lamina just inferior to

the facet may fracture. **A**, If spondylolytic fractures occur bilaterally, the unsupported superior vertebrae may translate anteriorly, producing spondylolisthesis. **B**, This fracture is called spondylolysis, which literally means spine lysis. (Modified from McNab I, McCullough J. *Backache*. 2nd ed. Baltimore, MD: Lippincott Williams & Wilkins; 1990.)

If the fracture is bilateral, the superior vertebral body, lacking facet support, may slide forward on the inferior vertebra. This anterior shift of one vertebra on another is called spondylolisthesis (Figure 28-50B). In young patients, the condition may be painful and the slippage can progress. Spinal fusion is the standard treatment for a progressive, painful spondylolisthesis.

Disk Herniation

Disk herniation is the result of extrusion of the nucleus pulposus through the annulus fibrosus. It occurs in adults 30 to 50 years of age (i.e., during the prime working years). The most frequently involved disks are at L4–L5 and L5–S1, the most mobile lumbar spinal segments. A ruptured L4–L5 disk will affect the L5 nerve root, and a ruptured L5–S1 disk affects the S1 root. In adults, the nucleus pulposus loses proteoglycans and water content, making it less resilient. In the aging process, the annulus fibrosus loses its elasticity, especially posteriorly, where it is thinnest. The combination of age-related changes and repeated minor trauma can cause tears in the annulus. If an annular tear is large, it will permit the extrusion of the nucleus pulposus. In some cases, the herniated disk material causes minimal symptoms. In others, the herniated disk material exerts direct pressure on the nerve root (Figure 28-51).



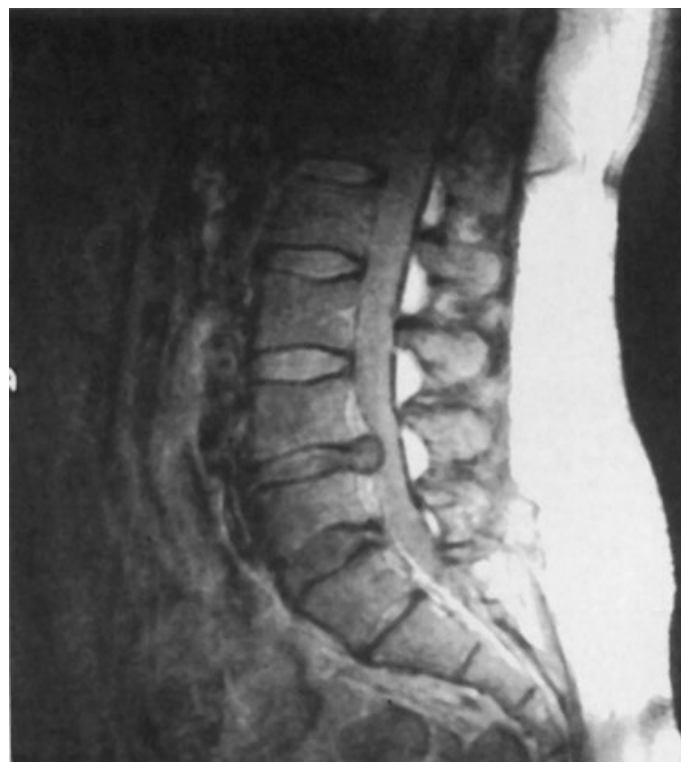

Figure 28-51 Magnetic resonance scan of a large L4–L5 herniated disk. The epidural fat plane is obliterated as the disk exerts extradural pressure on the thecal space. (From Lawrence PF. *Essentials of Surgical Specialties*. 3rd ed. Philadelphia, PA: Lippincott Williams & Wilkins; 2007.)

Clinically, patients complain of severe pain, often after bending to lift or while twisting with a heavy object. The pain emanates from the back or buttock and radiates into the leg and foot in a radicular (nerve root), dermatomal distribution. The pain is accentuated by bending, sitting, and coughing. The supine straight-leg raising test places traction on the S1 nerve root and, to a lesser degree, the L5 root. This test reproduces the pain, which should radiate below the knee to be considered positive. Ankle dorsiflexion accentuates the pain (Lasègue maneuver), whereas ankle plantar flexion should not affect it. The latter test is helpful to exclude malingers. Radicular motor weakness, numbness, and reflex diminution provide objective evidence of nerve root compression (Table 28-4). When a large amount of disk is extruded into the spinal canal, it may compress more than one nerve root. When multiple nerve roots are involved, the clinical picture may be confusing because of overlapping patterns of pain and functional losses. Loss of bowel and bladder continence is a result of a central disk herniation compressing multiple S1–S4 roots. Called the **cauda equina syndrome**, this condition is a surgical emergency demanding decompression to prevent permanent incontinence.

TABLE 28-4 Lumbar Lesions and Associated Radicular Abnormalities

Location	Abnormality
L4 Nerve Root	
Pain/numbness	Medial leg and ankle
Sensory	Hypesthesia, medial leg, and ankle
Motor	Weak ankle dorsiflexion or weak quadriceps (knee extension)
Reflex	Decreased knee jerk
L5 Nerve Root	
Pain/numbness	Lateral calf and dorsal foot
Sensory	Hypesthesia, dorsal foot, great toe
Motor	Weak extensor halluc longus
Reflex	Usually none; decreased posterior tibial tendon reflex possible (but that reflex present in only 20% of normal patients)
S1 Nerve Root	
Pain/numbness	Posterior calf, lateral and plantar foot
Sensory	Hypesthesia, lateral foot
Motor	Weak toe and ankle flexors, foot evertor
Reflex	Decreased ankle jerk

MRI of the lumbosacral spine is the diagnostic test of choice to define the anatomic location of disk material for patients considered for surgery with unremitting leg pain or progressive neurologic deficit. CT is less sensitive and specific but may localize pathology. Myelography, the injection of water-soluble dye into the epidural space, is rarely used unless MRI is not available.

Spinal Stenosis

The spinal facets are synovial joints and are subject to degenerative arthritic changes. As the disks narrow, there are increased forces on the facet joints. The facet joints narrow and they develop marginal osteophytes. The development of hypertrophic facet joint osteophytes narrows the space available for existing nerve roots and may irritate or compress them. The narrowing of the disk may allow the ligamentum flavum to buckle into the spinal canal. This combination of folds of ligamentum flavum posteriorly and hypertrophic osteophytes anteriorly can cause encroachment of spinal canal or foraminal contents, causing symptoms of **spinal stenosis**.

Spinal stenosis is a pattern of back and leg pain attributed to narrowing of the spinal canal. The pain tends to begin after being upright or walking for a period of time. It does not tend to diminish unless the patient sits down or lies down. This feature usually distinguishes it from vascular claudication, where the pain usually dissipates by standing still for a short period. This pattern of pain is referred to as neurogenic claudication. It tends to affect people with extensive degenerative disk disease who are usually over 65 years of age.

Surgery for spinal stenosis involves decompression of the spinal cord and roots. Careful preoperative evaluation is necessary to properly identify the location and extent of pathology. CT and MRI scans of several spinal levels are needed to define the pathology and extent of neural canal and foraminal compromise. Each disk space is evaluated for herniation and each facet joint for stenosis of the lateral recess of the spinal canal.

Other Conditions

There are many other causes of back pain. The medical history is extremely helpful in identifying the etiology of low back disorders. The differential diagnosis includes the following:

1. Disk herniation with nerve root irritation or neurologic deficit
2. Spinal stenosis
3. Vertebral infection
4. Primary or metastatic neoplasms; especially thyroid, lung, breast, renal, and prostate
5. Trauma (see Chapter 9)
6. Rheumatologic conditions (e.g., ankylosing spondylitis, rheumatoid arthritis, Reiter's disease)
7. Vascular disorders (e.g., aortic aneurysm, aortic dissection)
8. Psychogenic or malingering pain (vague history and bizarre gait with inconsistent physical findings suggest psychogenic causes)

Treatment

Nonsurgical Treatment

Most cases of back pain are mechanical. Nonsurgical measures that include analgesics, anti-inflammatories, and stretching and strengthening exercises are often effective. Patient education about the causes and nature of back pain is important. Instruction in proper postural mechanics and lifting techniques will prevent reinjury. Patients should be encouraged to take an active interest in and responsibility for their own back care.

Patients with back and referred leg pain may benefit from a short period of rest, analgesic and anti-inflammatory medications, and heat, followed by an active back exercise program. A brace may provide

symptomatic relief. The brace acts as a proprioceptive device, reminding the patient to lift and bend properly. The excessive use of bed rest and back braces is to be avoided because both can cause paraspinal muscle atrophy.

Nonsteroidal anti-inflammatory medications are useful for their analgesic and anti-inflammatory effects. Narcotic analgesics and antispasmodic agents are used with caution, especially with chronic back pain. Both of these classes of drugs mask symptoms and may cause chemical dependency.

The two absolute indications for surgical decompression are as follows:

1. When disk herniation causes a progressive neurologic deficit
2. When cauda equina syndrome is suspected with loss of bowel or bladder continence

The majority (>80%) of patients with a symptomatic lumbar disk herniation will improve with conservative treatment and not require surgery.

Surgical Treatment

Approximately 10% of patients with leg pain do not respond to conservative treatment. If leg pain persists for more than 2 months of conservative care, surgery may be considered. The results are better if surgery is performed within 6 months of the onset of symptoms. After 6 months, the patient becomes physically deconditioned and psychologically dependent. The candidate for surgery should have consistent physical and radiographic findings. Spinal surgery treats symptoms and does not reverse the degenerative processes of spinal aging and arthritis. Operations for disk herniations should be precisely defined. In patients with spinal stenosis, decompression is more extensive. All structures causing nerve root pressure, herniated disks, osteophytic spurs, and calcified ligaments, are surgically removed from each involved spinal level. The indications for spinal fusion in this setting are controversial. In patients with spinal instability from progressive spondylolisthesis or after anatomically extensive decompression, spinal fusion can be an effective stabilizing and palliative procedure.

CERVICAL SPINE

Degenerative disk disease and disk protrusion also occur in the cervical spine. The erosive synovitis of rheumatoid arthritis has an affinity for the mobile cervical spine.

Cervical Disk Protrusion

The combined effects of age-related disk degeneration and abnormal stresses can cause cervical disk herniations. When disk material presses on the posterior longitudinal ligament, symptoms of stiffness and neck pain may be referred to the scapular region. When the herniated disk material protrudes posterior and lateral to the posterior longitudinal ligament, it may impinge on a cervical nerve root. Consequently, it may cause radicular pain, numbness, focal motor weakness, and diminution or loss of upper extremity deep tendon reflexes (Table 28-5). The most commonly ruptured disks are at the C5–C6 and C6–C7 interspaces, where cervical flexion–extension motion is the greatest. Likewise, the respective C6 and C7 nerve roots are most often affected by cervical disk pathology.

TABLE 28-5 Cervical Lesions and Associated Radicular Abnormalities

Location	Abnormality
C5 Nerve Root	
Sensory	Hypesthesia of the lateral arm
Motor	Weak deltoid, biceps
Reflex	Decreased biceps reflex
C6 Nerve Root	
Sensory	Hypesthesia of the lateral forearm and palmar thumb
Motor	Weak wrist extension
Reflex	Decreased brachioradialis reflex
C7 Nerve Root	
Sensory	Hypesthesia of the long finger
Motor	Weak finger extension, triceps
Reflex	Decreased triceps reflex
C8 Nerve Root	
Sensory	Hypesthesia of the medial forearm and little finger
Motor	Weak finger flexion
Reflex	None
Myelopathy	Diffuse Hypesthesias
Sensory	Diffuse weakness, increased muscle tone, rigidity
Motor	Hyperreflexia with clonus
Reflex	Positive Hoffmann or Babinski sign

Nonoperative treatment involves rest, immobilization with a soft cervical collar, heat, and anti-inflammatory medication. Traction may help to alleviate nerve root pressure. Indications for surgical intervention are similar to those in the lumbar spine. Emergency decompressive surgery is indicated if there is spinal cord involvement (myelopathy) with hyperreflexia, ipsilateral weakness, contralateral numbness, or the presence of pathologic long tract reflexes (e.g., **Babinski** or **Hoffmann sign**).

Cervical Spondylosis

Degenerative disk changes cause disk space narrowing and increases the forces on the facet joints and joints of Luschka. Osteophytes form at the posterior disk margin, creating a “hard disk.” These bone spurs, called **Luschka’s joints**, can encroach on the spinal cord or peripherally on an individual nerve root (Figure 28-52). The clinical picture is similar to the herniation of the nucleus pulposus (soft disk), except that the onset of symptoms is more gradual. Treatment for degenerative cervical spondyloarthrosis is similar to that for cervical disk protrusion. When refractory to conservative treatment modalities, both conditions respond to anterior

cervical disectomy with a fusion.



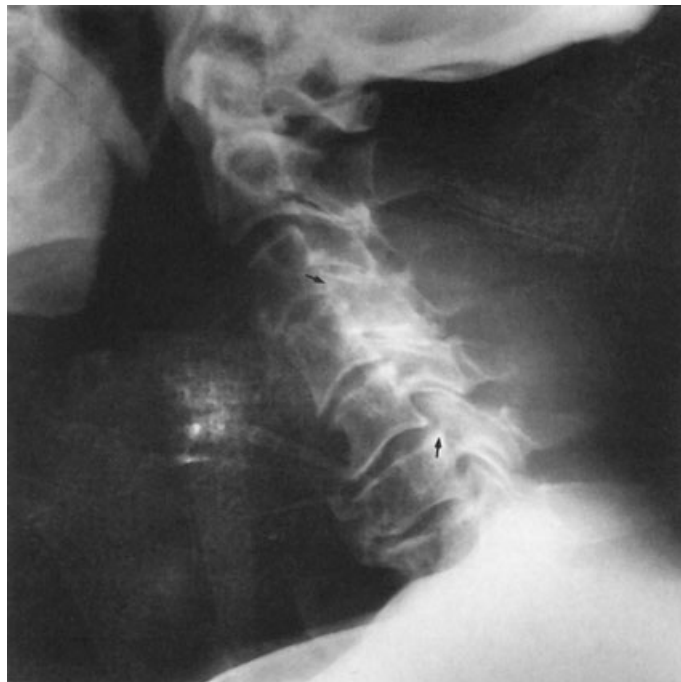

Figure 28-52 Osteoarthrotic cervical spondylosis with anterior vertebral body osteophyte formation and disk space narrowing. Posterior vertebral body osteophytes, also called Luschka (or uncovertebral) joints (*arrows*), can cause encroachment on the spinal cord. This is known as a hard disk. (From Lawrence PF. *Essentials of Surgical Specialties*. 3rd ed. Philadelphia, PA: Lippincott Williams & Wilkins; 2007.)

Rheumatoid Arthritis of the Cervical Spine

Rheumatoid arthritis often involves the synovial joints of the cervical spine. Progressive inflammatory destruction of bone, ligaments, and articular cartilage may cause cervical spine instability or neural compression.

Rheumatic cervical spine involvement usually assumes one of the following three patterns:

1. Rheumatoid inflammation and swelling of the small synovial joint between the atlas and the odontoid process can stretch the stabilizing transverse ligament and cause the atlantoaxial joint (C1–C2) to subluxate with flexion. The two vertebrae no longer move in synchrony, and this causes spinal canal narrowing and potential cord compromise by the posteriorly displaced dens.
2. Erosive synovitis between the atlas (C1 vertebra) and the occipital condyles causes cranial settling, and this may result in the protrusion of the odontoid process of the axis (C2) into the foramen magnum. This phenomenon is termed *occipitoatlantoaxial impaction*, and it can compress the spinal cord, causing long tract signs.
3. Finally, facet joint synovitis affecting any cervical vertebrae below the axis can cause segmental instability known as subaxial subluxation. This instability is demonstrated on lateral radiographs by abnormal vertebral body tilt or displacement in the AP direction.

The prevalence of cervical instability in patients with polyarticular rheumatoid arthritis is such that

flexion–extension lateral cervical spine radiographs must be obtained for any rheumatoid patient undergoing intubation for a general anesthetic. Neurologic involvement does not necessarily correlate with the degree of cervical vertebral subluxation. However, when neurologic impairment is caused by cervical instability, the treatment of choice is stabilization through surgical spine fusion. Most cases of rheumatoid neck pain, however, are successfully managed by nonoperative treatment modalities.

METABOLIC ENDOCRINE DISORDERS

Bone is a biphasic material consisting of an inert mineral and an organic matrix. The mineral is composed of calcium and phosphorus in a hydroxyapatite crystal $\text{Ca}_{10}(\text{PO}_4)_6(\text{OH})_2$. The organic matrix (osteoid) is composed primarily of type I collagen, which has high tensile strength. The mineral phase of bone resists compressive forces, whereas the organic collagen fiber phase provides reinforcement and resistance to bending and twisting stress (like the meshed wire in cement). Normal bone is 70% mineral and 30% organic matrix.

OSTEOPOROSIS

Bone strength depends on the amount of bone mineral per unit volume. In osteoporosis, the chemical composition of the bone is normal, but total bone mineral is more than 2 standard deviations below an age-matched control. The ratio of bone mineral to organic matrix is normal, but the absolute value of each is decreased. The bone is therefore weak, less dense, and predisposed to fractures with minimal trauma. The most common type of osteoporosis is the involutional senile type and is seen in postmenopausal, white females. The cause is unknown. Other conditions also result in osteoporosis (Table 28-6).

TABLE 28-6 Causes of Osteoporosis

Type	Examples
Involutional	Postmenopausal age
Nutritional deficiencies	Scurvy
Endocrine disorders	Hypogonadism Hyperparathyroidism Cushing's disease Hyperthyroidism
Drug use	Corticosteroids Methotrexate
Disuse	Prolonged bed rest Weightlessness
Inflammatory arthritis	Rheumatoid arthritis Ankylosing spondylitis Chronic infection (tuberculosis)
Malignant disease	Multiple myeloma Leukemia
Idiopathic	

Osteoporosis is second to arthritis in causes of musculoskeletal morbidity in the elderly. The symptoms occur when bone mass is so compromised that the skeleton fractures as a result of the mechanical stresses of everyday life. Compression fractures of vertebral bodies or fractures of the proximal femur (hip; see Figure 28-18), humerus, and distal radius (Colles; see Figure 28-15) are often the first manifestations of osteoporosis. These patients should be screened for the medically treatable causes of osteoporosis and a bone mineral density scan should be obtained to help quantify the severity of their disease. Exercise, dietary calcium, and vitamin D supplements (and estrogen in early postmenopausal women) can be effective prophylaxis against the bone loss of osteoporosis. Diphosphonates and calcitonin can be used to treat this condition and have been shown to increase bone mineral density and decrease fracture rates. Adequate calcium intake during the growing years as well as a healthy level of physical activity are the current long-term prevention strategies.

OSTEOMALACIA

Osteomalacia is the result of a deficiency in the mineral content of bone. In contrast to osteoporosis, the amount of bone matrix per unit volume is normal. However, the matrix that is present is incompletely calcified. Clinically and radiographically, osteoporosis and osteomalacia are similar. Often the distinction is made by bone biopsy and histomorphometry, an analytic technique that requires ultrathin, nondecalcified, tetracycline-labeled bone biopsy specimens. In osteomalacia, wide osteoid seams of unmineralized bone are detected. The ratio of bone mineral to organic bone matrix is decreased because there is a mineral deficiency. In osteoporosis, the ratio of bone mineral to matrix is normal because the quantity of both is deficient.

Inadequate bone mineralization can result from inadequate dietary vitamin D or calcium intake, gastrointestinal malabsorption of calcium, problems with the enzymatic conversion of vitamin D, or defective renal calcium and phosphorus handling (Table 28-7). Correctable defects in the calcium pathway can be screened by obtaining levels of serum calcium and phosphorus, blood urea nitrogen, and creatinine, which may detect gastrointestinal, endocrine, or renal causes. In addition to the generalized decrease in bone density seen radiologically, a band of bone rarefaction, called a Looser zone, is typical of osteomalacia (Figure 28-53). The Looser zone represents a healing stress fracture and is most often noted in the femoral neck or pubic rami.

TABLE 28-7 Causes of Osteomalacia

Type	Examples
Dietary	Vitamin D deficiency (rickets)
Hereditary	Hypophosphatemic rickets
Gastrointestinal	Biliary disease Pancreatitis Celiac sprue Milk alkali syndrome Cirrhosis
Drug use	Phenytoin Barbiturates



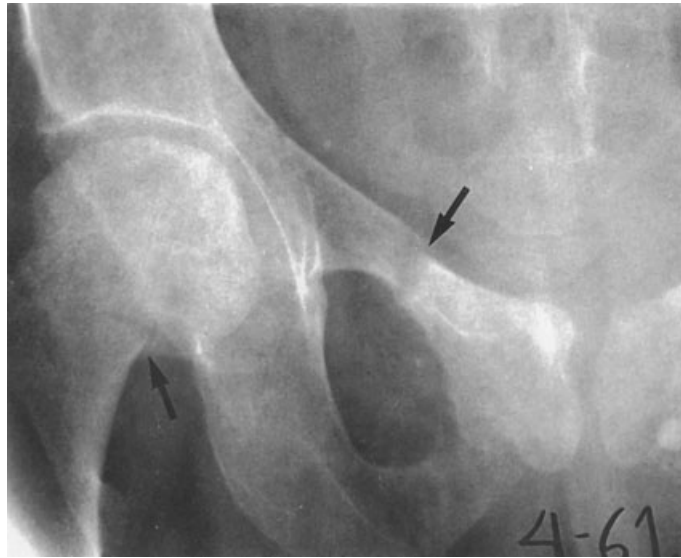

Figure 28-53 Looser line seen with osteomalacia. The band of rarefaction in the superior pubic ramus and in the femoral neck (*arrows*) represents a stress fracture and is due to inadequate bone mineralization. (From Lawrence PF. *Essentials of Surgical Specialties*. 3rd ed. Philadelphia, PA: Lippincott Williams & Wilkins; 2007.)

The pediatric form of osteomalacia is called rickets and is caused by dietary vitamin D deficiency and lack of exposure to sunlight. This disease was common during the industrial revolution before the advent of child labor laws. Today, rickets is seen primarily in a genetic disease called vitamin D-resistant (hypophosphatemic) rickets, which is transmitted in an autosomal dominant pattern. In growing children, radiographs of osteomalacia (rickets) demonstrate widened growth plates and cupped metaphyses (Figure 28-54). Soft, undermineralized long bones may be abnormally bowed.



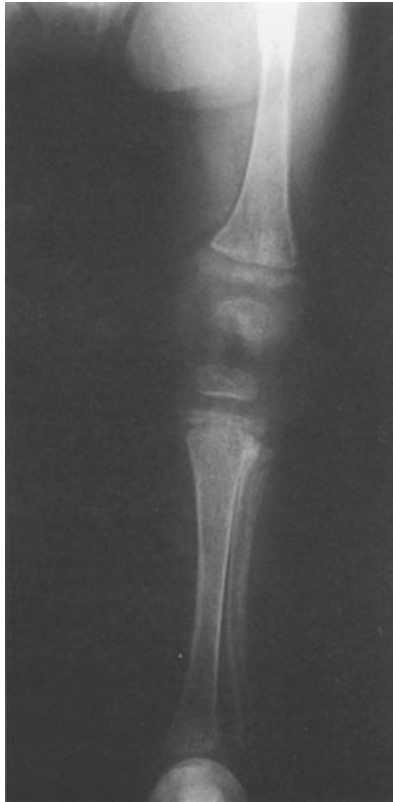

Figure 28-54 Rickets, the pediatric form of osteomalacia, is noted by diffuse osteopenia and abnormally wide growth plates. The soft bones may be bowed. (From Lawrence PF. *Essentials of Surgical Specialties*. 3rd ed. Philadelphia, PA: Lippincott Williams & Wilkins; 2007.)

HYPERPARATHYROIDISM

Hyperparathyroidism causes diffuse bony osteopenia. Parathyroid hormone is involved with the homeostasis of ionized calcium levels in the blood. In response to low serum calcium or high-serum phosphorus concentrations, parathyroid hormone increases calcium release from bone, calcium absorption by the intestines, and calcium reabsorption by the kidney (while decreasing renal absorption of phosphate). These changes cause a net increase in plasma calcium and a decrease in plasma phosphate levels. Primary hyperparathyroidism is due to an adenoma or hyperplasia of the parathyroid gland. Secondary hyperparathyroidism is due to chronic renal insufficiency with decreased phosphate excretion. Radiographs of hyperparathyroidism show diffuse bony rarefaction but also include disseminated focal osteolytic lesions of cortical bone called osteitis fibrosis cystica (Figure 28-55).



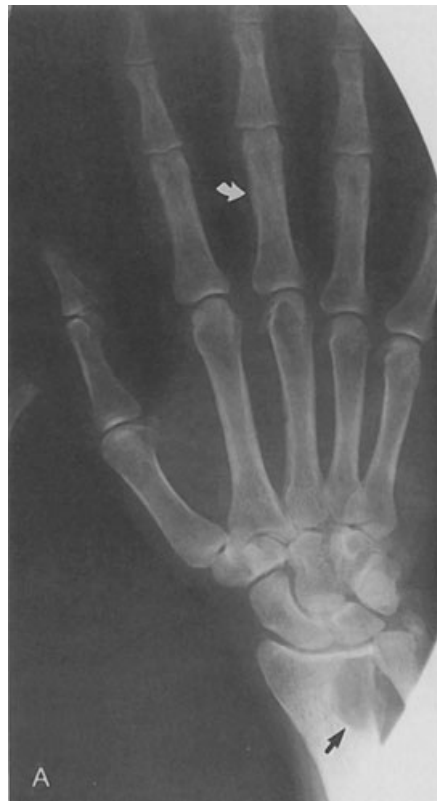

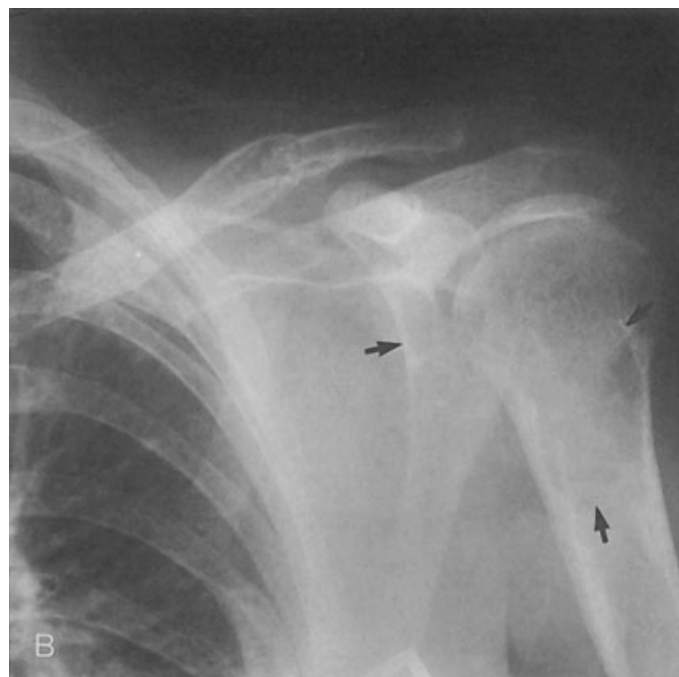

Figure 28-55 Primary hyperparathyroidism causes increased bone resorption to increase serum calcium levels. Radiographs of primary hyperparathyroidism show diffuse bone rarefaction. Note the phalangeal cortices (*curved arrow* in **A**) and multiple focal osteolytic lesions of cortical bone (*straight arrows* in **A** and **B**). This explains why the radiographic picture is described as osteitis fibrosis cystica. (From Lawrence PF. *Essentials of Surgical Specialties*. 3rd ed. Philadelphia, PA: Lippincott Williams & Wilkins; 2007.)

PAGET'S DISEASE

Paget's disease (osteitis deformans) is a disorder of unknown etiology characterized by excessive bone resorption and unregulated abundant bone formation. The involved areas of bone are highly vascular and can cause massive arteriovenous shunting with high-output cardiac failure. In the early (osteolytic) phase of the disease, bone resorption exceeds deposition. The bone is weak and may fracture and bend. Later, bone formation predominates (osteosclerotic phase) but is poorly organized. The bones become enlarged and thickened.

Patients with Paget's disease complain of bone pain, progressive lower limb bowing, or skull enlargement. Fractures through pagetic bone are prone to nonunion. Serum alkaline phosphatase levels secreted by bone-forming osteoblasts can be markedly elevated with Paget's disease. Microscopically, the bone is irregular, with a mosaic pattern of mature and immature bone. Radiographs show dense and irregular sclerotic bony trabeculae (Figure 28-56). Long bone fractures are characteristically transverse and begin as a crack on the convex or tension side of the deformed bone. In less than 1% of all cases of Paget's disease, these bone-forming cells undergo malignant degeneration into osteosarcomas. The majority of cases are asymptomatic and are discovered incidentally on pelvic radiographs, the pelvis being a frequent site of Paget's disease. The medical treatment of Paget's disease with calcitonin or diphosphonates is reserved for intractable bone pain, malignant hypercalcemia, cardiac failure, or neural involvement from bony foraminal hypertrophy in the spine.



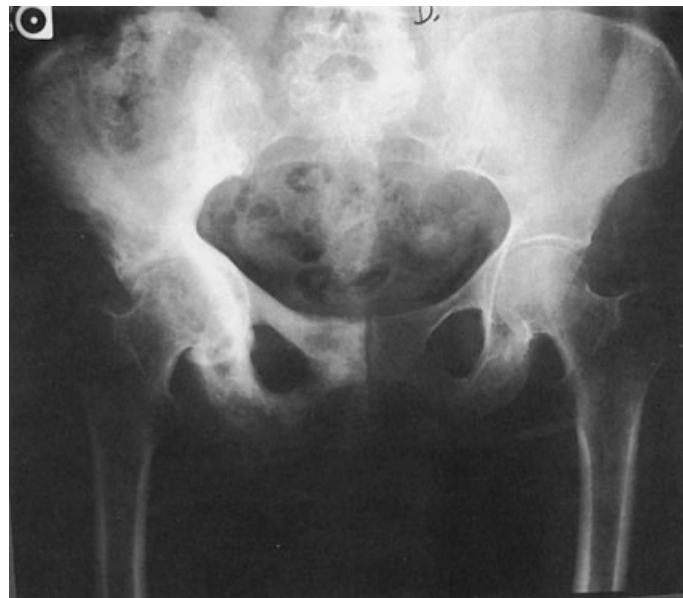

Figure 28-56 Paget's disease. The dense irregular sclerotic bony trabeculae signify the excessive, unregulated formation of bone. The bone is brittle and may fracture pathologically. (From Lawrence PF. *Essentials of Surgical Specialties*. 3rd ed. Philadelphia, PA: Lippincott Williams & Wilkins; 2007.)

NEOPLASMS OF BONE

Tumors arising from musculoskeletal tissues are rare. However, bone involvement with metastatic tumor is common in patients older than 50 years. Primary tumors of breast, prostate, lung, kidney, and thyroid often metastasize to bone. The sites of tumor metastasis are typically those bones involved with hematopoiesis and those with a rich blood supply, such as the spine, ribs, skull, pelvis, and long bone metaphyses. Metastases

from breast and prostate may be either osteoblastic (inducing bone formation) or osteolytic (inducing bone resorption). Metastases from lung, kidney, thyroid, or gastrointestinal tract are usually osteolytic.

The most frequent primary bone tumors and their tissue of origin are listed in Table 28-8. Table 28-9 describes their salient features. The evaluation of primary or secondary bone tumors should be systematic and multidisciplinary. Before treatment is initiated, the physician must define the tumor according to its histology, its anatomic relationships to neuromuscular compartments and perivascular spaces, and the likelihood and mode of its metastatic spread.

TABLE 28-8 Primary Bone Tumors and Their Tissue of Origin

Tissue of Origin	Bone Tumor	
	Benign	Malignant
Bone	Osteoid osteoma	Osteosarcoma
Cartilage	Osteochondroma Enchondroma	Chondrosarcoma
Fibrous tissue	Fibroma	Fibrosarcoma
Marrow elements	Eosinophilic granuloma	Myeloma Ewing's sarcoma
Uncertain	Giant cell tumor	Aggressive giant cell tumor

TABLE 28-9 Salient Features of Common Bone Tumors

Tumor	Main Symptoms	Age	Common Sites	Radiographic Appearance	Other
Benign					
Osteoid osteoma	Pain, often relieved by aspirin	<30 y	Femur and tibia	Small, radiolucent area <1 cm surrounded by zone of dense sclerosis	–
Osteochondroma	Palpable lump; may interfere with tendon function	Adolescence	Long bone metaphysis	Sessile or pedunculated bone excrescence; cartilage not seen unless calcified	Pain or increase in size suggests malignant change
Enchondroma (chondroma)	Swelling or pain with a pathologic fracture	Any age	Metaphysis of tubular bones of hands and feet; may be single or multiple (Ollier's disease)	Well-demarcated area of radiolucency that may contain specks of calcification	Malignant transformation is more common with multiple cartilage lesions (osteochondromas or enchondromas)
Nonossifying fibroma (fibrous cortical defect)	Asymptomatic unless pathologic fracture occurs through it	<30 y	Cortical metaphysis of the distal femur or tibia	Well-demarcated, radiolucent, multilocular area adjacent to cortex	Ossifies with skeletal maturation
Giant cell tumor (osteoclastoma)	Pain and swelling near joint	20–40 y	Epiphyseal, especially distal	Epiphyseal, eccentric expanding; expands to involve	Often aggressive; should be treated

			femoral, radius, or proximal tibial epiphysis; after growth plate has closed	metaphysis	as a malignant lesion
Malignant					
Osteosarcoma	Tender mass; pain worse at night	Bimodal; before 30 y and after 50 y because of malignant change in Paget's disease	Metaphyseal; half affect distal femur and proximal tibia	Irregular, destructive lesion with radiodense osteoblastic or radiolucent osteolytic areas; periosteal new bone formation juxtaposed to a cortex that is permeated and destroyed; neoplastic bone spicules perpendicular to bone radiating in a sunburst pattern	Slightly more common in men than women
Chondrosarcoma	Increasing mass; dull, aching pain	40–60 y	Central sites; pelvic and shoulder girdle	Permeative radiolucent lesion with calcific densities	Malignant transformation of preexisting enchondroma or osteochondroma, especially if multiple
Fibrosarcoma	Painful, destructive lesion	Adolescence and young adulthood	Metaphyseal regions of long bones	Poorly defined, destructive, radiolucent lesion	–
Myeloma	–	45–65 y	Red marrow areas of the skeleton	Osteopenia, spinal compression fractures with minimal trauma	Most common primary malignant bone tumor of plasma cell origin; Bence Jones proteinuria, serum and urine protein electrophoresis
Ewing's sarcoma	Enlarging, painful, soft tissue mass	10–15 y	Diaphysis of femur; ilium, tibia, humerus, fibula, ribs	Destructive bony lesion; onion skin layers of periosteal new bone formation	May be mistaken for osteomyelitis clinically and histologically

The most common primary tumor of bone is multiple myeloma. It occurs in late adulthood. Patients may present with fatigue, bone pain, or, rarely, with a pathologic fracture. Clinical assessment involves general physical examination, routine blood work (including ESR), and urine for Bence Jones proteins. Protein electrophoresis should also be carried out. A medical oncologist should be consulted as soon as the diagnosis of multiple myeloma is suspected.

EVALUATION

The history is of great importance. It should include the patient's age, medical conditions associated with

bone tumors (e.g., Paget's disease, dermatomyositis, prior radiation exposure), systemic symptoms (e.g., weight loss, bleeding diathesis, fever), and occupation (which may explain an unusual environmental exposure). Lifestyle and personal expectations are also important in selecting therapy. The physical examination should note the color and temperature of overlying tissues, and the size, degree of tenderness, and mobility of the tumor if it is palpable. A tumor that is confined to bone may have no abnormal physical findings.

A complete blood count and differential help to exclude infection and hematologic malignancies. Usually, laboratory studies can detect other organ system involvement and determine the patient's overall medical condition. Liver function studies and measurements of uric acid (DNA turnover), alkaline phosphatase, calcium, and phosphorus are helpful in the evaluation of processes that form or destroy bone. With carcinoma of the prostate, a prostate-specific antigen level is measured before a rectal examination is undertaken. If myeloma is suspected, serum protein electrophoresis is obtained.

The plain-film radiograph provides many clues about the behavior of the tumor. It may show a well-demarcated lesion with a reactive zone of bone formation or undemarcated lesion with bone destruction and little surrounding bone formation (Figure 28-57). Defining the specific bone and region of involvement (epiphysis, metaphysis, or diaphysis) aids in diagnosis (see Table 28-9) and staging. Subsequent radiographic investigation with bone scan, CT, MRI, or other specialized techniques is directed by suspicions generated from the plain-film radiograph. A bone scan is often an excellent screening test for metastatic disease. Radioactive, isotopically labeled technetium-99m pyrophosphate is incorporated into regions of active bone formation or increased vascularity. In multiple myeloma, however, the bone scan is characteristically negative and shows no increased uptake. CT provides the best definition of cortical bone. It can detect cortical penetration and intraosseous detail. The CT scan is the preferred method of evaluating the lung for small pulmonary lesions. With contrast enhancement, a CT scan can define the relation between a tumor and the surrounding neurovascular structures. MRI is used to evaluate the intramedullary (marrow) extent of a tumor. The MRI also yields the best definition of soft tissue and neurovascular tumor relationships. Angiography is used to identify vascular lesions, which can then be embolized to shrink tumor mass and decrease blood loss before a surgical resection. These special imaging techniques are obtained before biopsy.



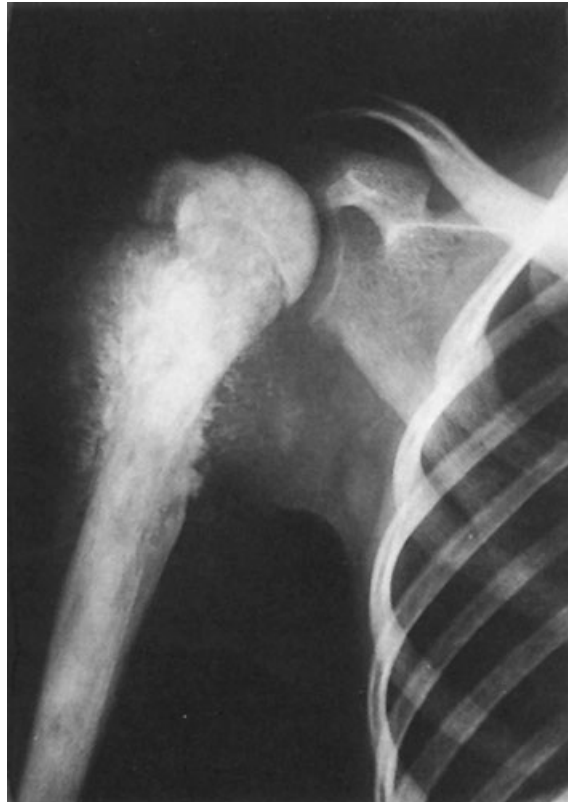

Figure 28-57 Osteogenic sarcoma of the proximal humerus metaphysis showing an aggressive, expanding, poorly demarcated, bone-forming lesion. (From Lawrence PF. *Essentials of Surgical Specialties*. 3rd ed. Philadelphia, PA: Lippincott Williams & Wilkins; 2007.)

A surgical biopsy is performed to obtain tissue for histologic diagnosis. A biopsy may be obtained with open or closed (needle) techniques and should be performed by the surgical team responsible for definitive tumor treatment. The biopsy incision is placed so that it can be resected in total and not compromise the definitive procedure. An open biopsy incision is generally directed in the longitudinal bone axis over the tumor. To prevent contamination and tumor spread, extensive muscular dissection and neurovascular structures are avoided, although meticulous hemostasis is maintained. When possible, an intraoperative frozen section is obtained to ensure that an adequate tissue specimen has been sampled. In closed biopsies, either a fine-needle aspiration is used to remove cells for cytology or a tissue core is obtained for routine histologic preparation.

TREATMENT

The treatment of bone tumors depends on the tissue diagnosis, the degree of cell anaplasia, the extent of spread, the patient's medical condition, and the sensitivity of the tumor to treatment modalities. These modalities include surgery, chemotherapy, and radiotherapy.

Benign tumors are cured by local excision. If tumor resection will compromise the structural integrity of the bone (i.e., femoral neck), bone grafting or implant reinforcement will be necessary. Metastatic lesions may be palliated with local radiation. When a lesion occupies greater than 50% of a bone's cortical diameter, a pathologic fracture is imminent. Prophylactic fixation is preferable with impending pathologic fractures

because patient morbidity and mortality are higher after fracture.

Generally, malignant bone tumors are resected with wide or radical surgical margins. Adjuvant chemotherapy and radiation therapy are used to eradicate tumor micrometastases that are assumed to be present. In some centers, reconstructive techniques using bone and joint allografts alone or in combination with customized prosthetic joint replacement are used to salvage limbs (limb sparing) and maximize patient function. Limb salvage techniques should never compromise the eradication of the neoplasm.

GAIT

Normal ambulation is efficient and conserves energy. Abnormal ambulation is inefficient, requires increased energy expenditure, and usually is a manifestation of neuromuscular pathology. Gait observation and analysis is thus an essential part of the musculoskeletal examination.

A normal gait cycle (Figure 28-58) extends from the heel strike of one foot to the next heel strike of the same foot. The normal cycle is divided into the stance phase (60% of the cycle), when the foot is in contact with the ground, and the swing phase (40% of the cycle), when the foot is off the ground. The stance phase begins at heel strike, is followed by foot flat, and ends with toe-off. The swing phase is marked by advancement of the limb to the next heel strike. The stride length is the distance covered during one gait cycle (heel strike to ipsilateral heel strike). The step length is the distance between the heel strike of one foot and the heel strike of the contralateral foot. Because the pelvis and trunk as well as the muscles and joints of the lower limb are involved in gait, abnormalities in these regions may indicate gait abnormalities.

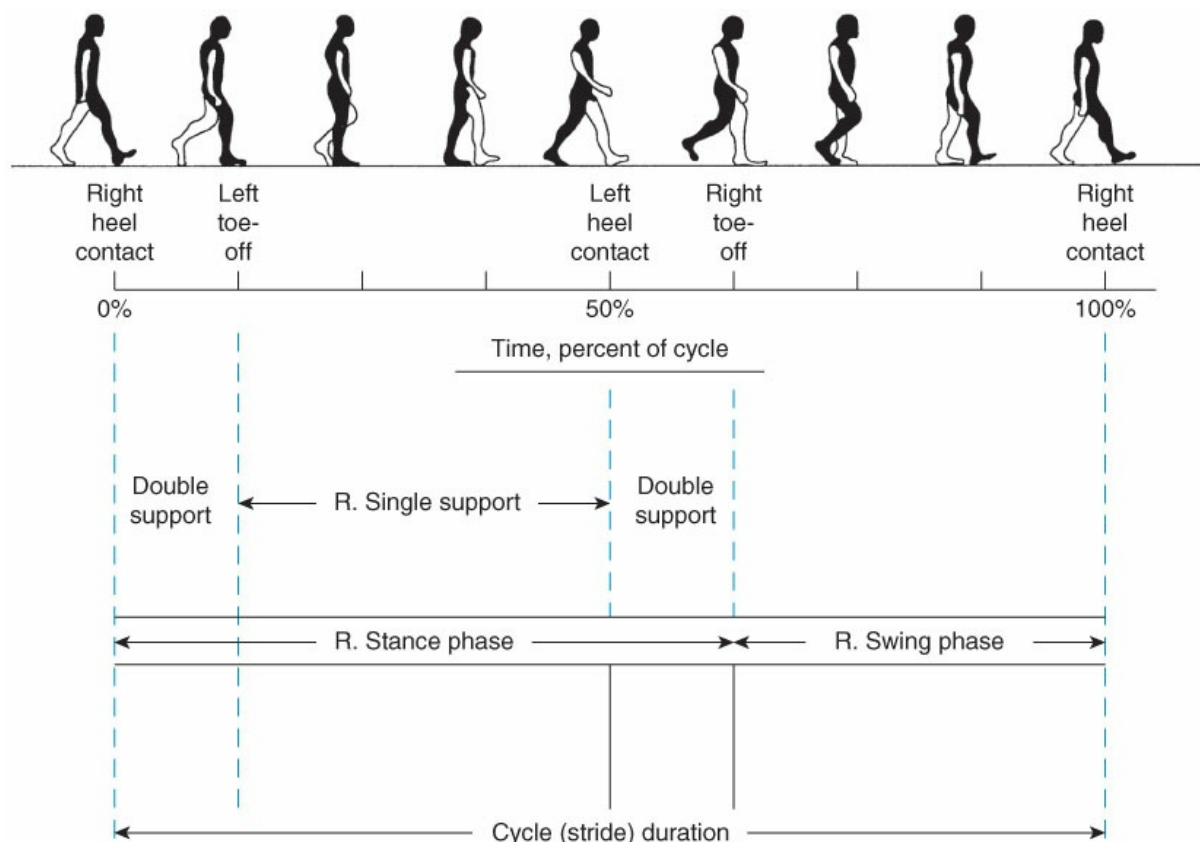

Figure 28-58 The gait cycle. (Modified from Phillips WA. The child with a limp. *Orthop Clin North Am*.

An abnormal gait is often called a limp. Most gait abnormalities are detectable during the stance phase, when body weight is supported by one lower extremity. During stance, pain, muscle weakness, and joint abnormalities produce their maximal effect. The typical reaction to pain is to quickly unload the affected leg. Thus, an antalgic (pain-relieving) gait is manifest by a decreased stance phase of the affected limb. The swing phase of the limb opposite is also decreased, resulting in a shortened step length.

Muscle weakness has significant effects on gait. Quadriceps weakness interferes with the ability to lock the knee in full extension before heel strike. To compensate, the patient will push the thigh backward with the hand. Weakness of the foot and ankle dorsiflexors will not allow the controlled placement of the foot after heel strike to the foot flat position. This results in a foot slap gait as the foot slaps to the ground after heel strike. Likewise, paralysis of the foot and ankle dorsiflexors caused by peroneal nerve palsy will cause the patient to bring the knee up higher than normal during the swing phase so the toes clear the ground. This motion may result in a steppage gate. Other compensatory mechanisms for clearing a dropped foot include elevating the ipsilateral pelvis (hip-hike gait) or swinging the leg out to the side (circumduction gait). A weak gluteus maximus, which serves as a hip extensor, causes the trunk to collapse forward during midstance. The patient will compensate by thrusting the trunk posteriorly in what is called an extensor lurch or gluteus maximus gait. Weakness of the hip abductor muscles (gluteus medius and minimus) allows the contralateral pelvis to sink downward during stance. To compensate, the patient's torso lurches laterally over the weak hip in what is known as Trendelenburg or gluteus medius gait. Weakness of the calf muscles (gastrocnemius and soleus) prevents the normal propulsive toe-off push and is manifest as a flat-footed or calcaneal gait.

Joint abnormalities that interfere with the normal range of toe, metatarsophalangeal, ankle, knee, or hip joint motion also adversely affect gait. For example, an equinus (plantar flexion) ankle contracture causes knee hyperextension during the stance phase of ambulation.

Armed with knowledge of gait mechanics and a critical eye, the clinician can distinguish many of these gait patterns when observing a group of people. An abnormal gait pattern may provide the first clue in the diagnosis of a neuromuscular disease process.

SUGGESTED READINGS

- American Academy of Orthopaedic Surgeons. Primary total hip arthroplasty: everything you need to know. *AAOS Instructional Course Lectures*; March 2016; Orlando, Florida.
- American Academy of Orthopaedic Surgeons. Principles of open fracture management. *AAOS Instructional Course Lectures*; March 17, 2017; San Diego, California.
- Bronstein R, Schaffer JC. Physical examination of the knee: meniscus, cartilage, and patellofemoral conditions. *J Am Acad Orthop Surg*. 2017;25(5):365–374.
- Lieberman JR, Heckmann N. Venous thromboembolism prophylaxis in total hip arthroplasty and total knee arthroplasty patients: from guidelines to practice. *J Am Acad Orthop Surg*. 2017;25(12):789–798.
- Morris BJ, Mir HR. The opioid epidemic: impact on orthopaedic surgery. *J Am Acad Orthop Surg*. 2015;23(5):267–271.

Sample Questions

Questions

Choose the best answer for each question.

1. Which of the following joints are most prone to septic arthritis during childhood?
 - A. Ankle
 - B. Knee
 - C. Hip
 - D. Wrist
 - E. Base of thumb
2. Radiographic features of degenerative joint disease include all of the following except one. Which of the following is the exception?
 - A. Localized joint space narrowing
 - B. Marginal erosions
 - C. Subchondral sclerosis
 - D. Osteophytes
 - E. Subchondral cysts
3. Radiographic features of inflammatory joint disease include all of the following except one. Which of the following is the exception?
 - A. Generalized joint space loss
 - B. Periarticular osteopenia
 - C. Marginal erosions
 - D. Osteophytes
 - E. Soft tissue swelling
4. Which of the following bone or portion of bone is LEAST likely to be affected by osteonecrosis?
 - A. Femoral head
 - B. Talus
 - C. Olecranon
 - D. Lunate
 - E. Scaphoid
5. The majority of episodes of low back pain resolve over time. What percentage of low back pain episodes resolve by 3 months following onset?
 - A. 51%
 - B. 60%
 - C. 70%
 - D. 80%
 - E. 90%

Answers and Explanations

1. Answer: C

In children, septic arthritis occurs as an extension of hematogenous osteomyelitis. The joints commonly involved are those in which the metaphysis resides within the joint capsule: the hip, elbow, and shoulder. Because the metaphysis is enclosed in the joint capsule, what begins as osteomyelitis can erupt through the cortex to involve the joint in the septic process. For more information on this topic, please see the section on Septic Arthritis.

2. Answer: B

Marginal erosions are not a feature of degenerative joint disease. Erosions are typical of inflammatory joint disease. The radiologic hallmarks of osteoarthritis are as follows: localized joint space narrowing, subchondral bone sclerosis, osteophytes, subchondral cysts. For more information on this topic, please see the section on Osteoarthritis.

3. Answer: D

Osteophytes are typical of degenerative joint disease. All the other features are typical of inflammatory joint disease. Soft tissue swelling and periarticular osteoporosis are the early signs of rheumatoid arthritis. Diffuse cartilage destruction leads to generalized joint space narrowing and bone erosions at the site of synovial attachments. Joint deformity, cystic bone destruction, and joint ankylosis mark end-stage disease. Hypertrophic osteophytes are rare in rheumatoid arthritis. For more information on this topic, please see the section on Rheumatoid Arthritis.

4. Answer: C

The olecranon is not prone to osteonecrosis, whereas the other bones are prone to it. Interruption of the blood supply to bone results in bone cell death (osteonecrosis or avascular necrosis). Traumatic causes of osteonecrosis have been discussed and involve vascular injury or interruption of the blood supply to bones. The femoral head, talus, carpal lunate, and scaphoid are prone to avascular necrosis. These bones are all extensively covered by articular cartilage and have limited soft tissue attachments. For more information on this topic, please see the section on Complications of Fracture Healing.

5. Answer: E

The vast majority of episodes of low back pain resolve within 3 months. Contrary to popular opinion, the vast majority of low back pain is not due to a “slipped disk.” In 80% to 90% of patients with low back pain, the pain is of unknown etiology and the pathology remains obscure. Fewer than 10% of patients experience pain in the sciatic nerve (L5–S3) distribution (“sciatica”). Only 1% to 2% of patients require surgical treatment for a disk herniation. With symptomatic care, 50% improve in 2 weeks and 90% in 3 months. For more information on this topic, please see the section on Etiology of Low Back Pain.

Urology: Diseases of the Genitourinary System

Isaac Yi Kim and Chad A. Lagrange

Urology is the field of medicine focusing on the surgical and medical treatment of diseases of the male and female genitourinary systems as well as the reproductive systems of men. This chapter reviews the anatomy, diseases, and treatments of common urologic conditions.

PROSTATE

Anatomy and Physiology

The normal prostate gland is located just distal to the bladder neck and surrounds the urethra for a distance of 2 to 3 cm. The membranous urethra, which is surrounded by the external urinary sphincter, is located just distal to the prostatic urethra. The ejaculatory ducts empty into the prostatic urethra at the level of the verumontanum (pronounced *vee-roo-mon-tán-um*), a small midline portion of the prostate that protrudes into the prostatic urethra seen readily during cystoscopy (Figure 29-1). The prostate gland is anatomically divided into zones that can be distinguished both histologically and grossly. The transition zone enlarges substantially in men with benign prostatic hyperplasia. The peripheral zone is the origin of nearly 90% of prostatic cancers.

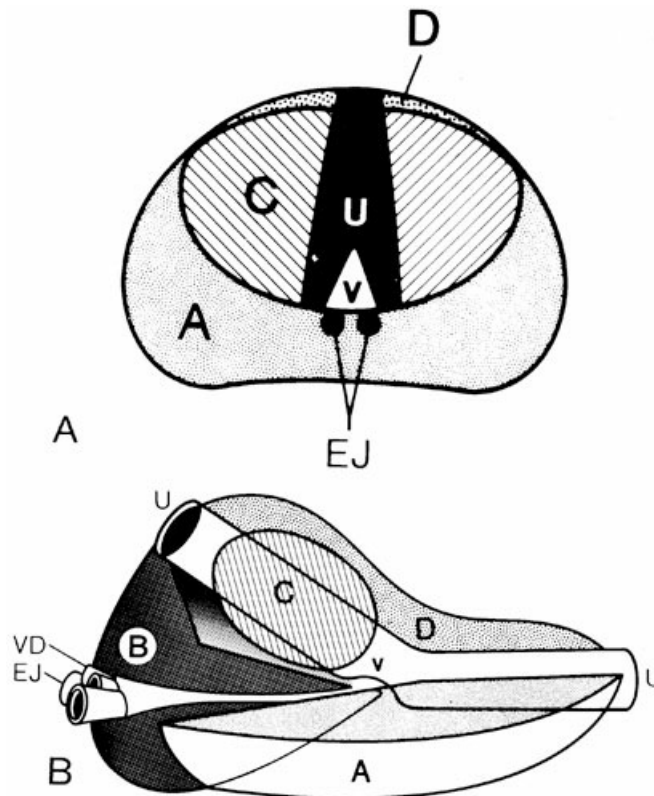

Figure 29-1 A, Schematic transverse image of the midportion of the prostate. C, central zone; B, Schematic longitudinal representation of the prostate. A, peripheral zone; B, central zone; C, transition zone; D, anterior fibromuscular stroma; U, urethra; V, verumontanum; EJ, ejaculatory ducts; VD, vas deferens. (From Lawrence PF. *Essentials of Surgical Specialties*. 3rd ed. Philadelphia, PA: Lippincott Williams & Wilkins; 2007.)

The blood supply to the prostate originates primarily from branches of the hypogastric artery that enter the prostate posterolaterally (Figure 29-2). A large dorsal vein complex draining the penis is located on the anterior surface of the prostate. The puboprostatic ligaments anchor the prostate gland anteriorly to the pubic bone. Microscopically, the prostate gland is composed of glandular epithelium contained within a fibromuscular stroma.

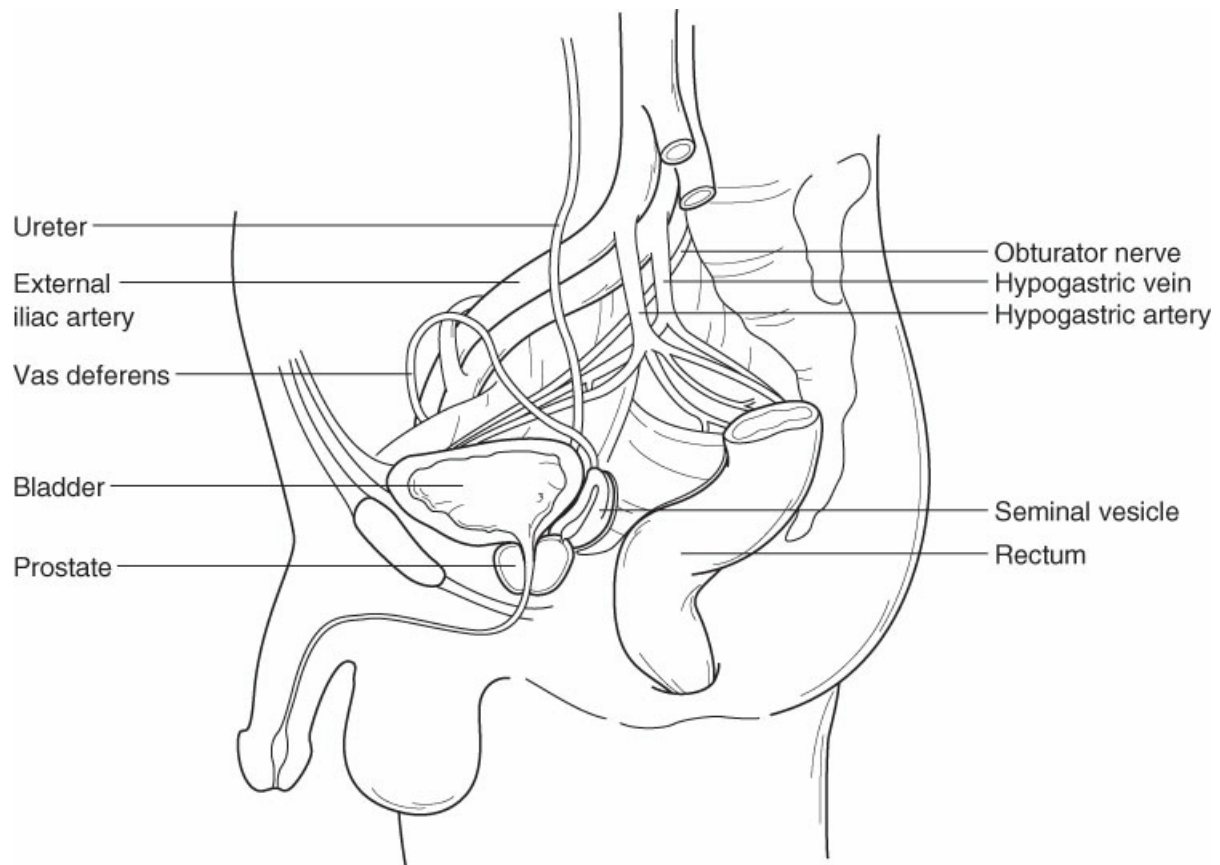

Figure 29-2 Sagittal view of male pelvic anatomy showing the relation of the prostate gland to adjacent pelvic structures. (From Lawrence PF. *Essentials of Surgical Specialties*. 3rd ed. Philadelphia, PA: Lippincott Williams & Wilkins; 2007.)

Secretions from the prostate gland account for approximately 20% of the volume of a normal ejaculate. The prostatic fluid provides nutrients that are necessary for normal sperm motility and function. The prostate remains relatively dormant from birth until puberty and then begins to function as an exocrine gland. Enlargement begins in the fourth decade of life and may lead to benign prostatic hyperplasia.

Prostatitis

Prostatitis is an inflammatory condition of the prostate that may be bacterial in origin but often has no defined etiologic agent. Symptoms include prostatodynia, a symptom complex consisting of an aching perineal discomfort, urinary frequency, urgency, and dysuria, as well as more classic obstructive symptoms (e.g., urinary hesitancy, dribbling, difficulty emptying the bladder). A distinction between bacterial and nonbacterial prostatitis cannot reliably be made on the basis of symptoms alone.

Acute Prostatitis

Acute prostatitis is a relatively unusual bacterial infection of the prostate that may have protean manifestations. The disease typically occurs after the second decade of life and is characterized by rapidly developing symptoms of fever, back and perineal pain, chills, and dysuria. On physical examination, the prostate gland is swollen and often described as boggy, sometimes warm to the touch because of

inflammation, and often exquisitely tender. The urine sediment shows white blood cells and the serum white blood cell count may be increased. Patients may present in acute urinary retention because of severe prostatic edema.

The infectious agent is usually a Gram-negative bacterium, most often *Escherichia coli*. Treatment consists of broad-spectrum antibiotics. Because antibiotics do not penetrate the prostate well, antibiotics are usually required for few weeks. When acute prostatitis is associated with urinary retention, catheterization of the bladder is required, however, because placing a catheter transurethrally could lead to an exacerbation of the condition, it is usually recommended to place the catheter suprapubically. In some cases, infection of the prostate can progress, leading to the formation of an abscess that can be diagnosed by fluctuance on digital rectal examination, or on imaging studies such as a computed tomography (CT) scan. The treatment of an abscess, in addition to that described previously, is transurethral unroofing with a resectoscope (most common treatment) or needle aspiration by transrectal ultrasonography (TRUS).

Chronic Prostatitis

Chronic prostatitis has a more indolent clinical course than acute prostatitis. It is uncertain whether chronic bacterial prostatitis is a consequence of recurring independent infections or of failure to adequately eliminate an initial infection. Most often, there is no antecedent history of acute prostatitis. Patients typically present with discomfort in the perineum, back, or pelvis that is associated with urinary frequency, hesitancy, and dysuria. A voided urinalysis may show white blood cells. Prostatic fluid obtained by “milking” the urethra after digital prostatic massage characteristically has more than 10 white blood cells per high-power field. Cultures of prostatic fluid should be positive for bacteria before a diagnosis of chronic bacterial prostatitis can be made. Treatment consists of oral broad-spectrum antibiotics (e.g., trimethoprim-sulfamethoxazole, quinolone), often for a 6-week course. Voiding symptoms usually improve on antibiotics, but may recur after antibiotics are discontinued.

Nonbacterial Prostatitis

Nonbacterial prostatitis is a common and often frustrating problem for patients and physicians. The subjective manifestations may be indistinguishable from those associated with chronic prostatitis. However, no bacterial or other etiologic agent is consistently identified, although *Chlamydia trachomatis* is isolated in some patients. Frequently, there are no objective findings and the prostatic fluid is normal on microscopic examination. Treatment options may include antibiotics (despite the absence of a documented bacterial etiology), prostatic massage, and symptomatic treatment consisting of sitz baths and nonsteroidal anti-inflammatory drugs.

Benign Prostatic Hyperplasia

Epidemiology

Benign prostate hyperplasia (BPH) is a degenerative process of hyperplasia (proliferation in the number of cells) and hypertrophy (enlargement of the cells) of the prostate associated with voiding symptoms. The pathologic process primarily occurs in the transition zone and can be demonstrated histologically as early as the third decade of life. Symptomatic manifestations of BPH are uncommon before 50 years of age. There is no apparent causal association between BPH and other pathologic conditions of the prostate (e.g., prostatitis,

cancer). The natural history of BPH is poorly understood and variable. Significant spontaneous symptomatic improvement is relatively uncommon, but not all patients have progressive symptoms if left untreated. Histologic evidence of BPH is almost universal in aging men, but there is no direct correlation between prostate size and symptoms.

Clinical Presentation and Evaluation

Because of its anatomic position surrounding the urethra, enlargement of the prostate typically results in a relative bladder outflow obstruction. Classic obstructive symptoms are hesitancy in initiating voiding, a decrease in the force of the urinary stream, terminal dribbling, intermittence, or a feeling of incomplete bladder emptying. Because of compensatory bladder changes that may result from obstruction, typical irritating voiding symptoms (e.g., frequency, urgency, nocturia) are also common. The symptoms are usually of gradual onset and may progress to the point of acute urinary retention.

Digital rectal examination of the prostate often shows palpable enlargement. There may be some asymmetry of the prostate, but BPH characteristically has a smooth contour and a soft consistency. It is important to remember that marked enlargement of the prostate can occur without associated symptoms, and urologic consultation and evaluation is not indicated simply because of prostate enlargement on physical examination alone. Moreover, symptoms may occur without marked enlargement. In the absence of infection, a voided urinalysis is normal. A urine flow rate test shows diminished force of the urinary stream (usually <15 mL/second in symptomatic patients). An abnormal amount of urine in the bladder after voiding, termed **postvoid residual** (PVR), may be demonstrable by direct catheterization or ultrasonography. Intravenous pyelography (IVP), when obtained for other symptoms or signs, may suggest thickening of the bladder detrusor muscle (trabeculation); it may also show J-hooking of the distal ureters, which is caused by cephalad displacement by the enlarged prostate. However, IVP is not routinely obtained or indicated in the evaluation of uncomplicated BPH. A decompensated bladder with poor emptying is a relatively unusual manifestation of long-standing BPH; it could result in **hydronephrosis** and renal failure because of the chronically increased intravesical pressure. An endoscopic examination of the lower urinary tract called **cystoscopy** usually reveals **trilobar hyperplasia** or not infrequently a **median lobe** that causes urinary outflow obstruction via a “ball valve” mechanism.

Treatment

Occasionally, patients may have objective indications for treatment (e.g., renal failure, poor bladder emptying resulting in recurrent infection or bladder stones). However, symptomatic relief is the best reason to pursue treatment of BPH. Patients should be counseled that symptomatic improvement can be achieved with treatment in most patients, but that a lack of treatment does not necessarily imply progressive symptoms or detrimental consequences. Symptoms are usually quantified by administering the **American Urological Association symptom score** test. Improvement in symptom score is often used as an objective measure of treatment response. Because some patients tolerate marked symptoms with little bother, the degree of patient annoyance or bother with symptoms is most often the initiating factor for treatment.

Medical Therapy

With the advent of modern medical therapy that provides symptomatic benefit in most patients with BPH,

surgical treatment is much less frequently performed and is usually reserved for patients who do not tolerate or are unresponsive to medical management. α_1 -Adrenergic blockers are usually the first-line agent in medical management of BPH. The exact mechanism of action is uncertain, although α -adrenergic receptors are present in the bladder neck and prostatic urethra. Currently, four α blockers are used to treat lower urinary tract voiding symptoms: terazosin (Hytrin), doxazosin (Cardura), tamsulosin (Flomax), and silodosin (Rapaflo). Each agent is administered as a single daily dose. A favorable response can occur rapidly, sometimes within 24 hours of dose administration. Each of the available drugs is usually well tolerated, although drug-related weakness may occur and postural hypotension is occasionally observed.

Finasteride (Proscar) and dutasteride (Avodart) are 5 α -reductase inhibitors used for the treatment of symptomatic BPH. 5 α -Reductase converts testosterone to the active intracellular metabolite dihydrotestosterone. Consequently, these agents act by blocking androgenic activity on the prostate cells. A modest decrease in prostatic size (20% to 30%) occurs, and some patients have mild symptomatic improvement or a small increase in urinary flow rates. The drugs are well tolerated, with very few side effects, although a small percent of patients notice sexual dysfunction (e.g., decreased libido, impotence). Finasteride and dutasteride usually lower serum **prostate-specific antigen**, a marker for prostate cancer. When a patient is taking one of these drugs, serum prostate-specific antigen should be doubled to calculate a useful relative value. In comparative studies, finasteride was less effective than α -adrenergic blocking drugs in relieving lower urinary tract symptoms when the overall prostate size is <50 g. For men with large prostates, the drugs show equal efficacy, but response may not be observed with finasteride until after several months of usage. Most recently, it has been suggested that the combination of α_1 -adrenergic blocker and 5 α -reductase inhibitor is the best medical treatment for BPH.

Surgical Therapy

The surgical removal of obstructing prostatic tissue may be performed through an open/robotic or a transurethral route. An open/robotic surgical approach is usually chosen for patients with a very large (>100 g) prostate size. The enlarged prostatic adenomatous tissue is enucleated by sharp and blunt dissection through either the bladder (suprapubic prostatectomy) or the prostatic capsule (simple retropubic prostatectomy). During surgery for BPH, the capsule of the prostate is not removed and there is no disruption of urethral continuity.

More often, the transurethral route is chosen for the performance of **transurethral prostatectomy** (TURP). An electrocautery loop is used to successively remove prostatic tissue under direct visualization. The resection is usually carried to the level of the prostatic capsule, and all obstructing tissue is removed. Alternatively, a transurethral incision of the prostate may be performed in patients with small glands. With either technique, hemostasis is obtained with electrocautery.

Usually, the patient is hospitalized for one or two evenings after TURP; patients should be voiding well at the time of hospital discharge. The risk of incontinence is low (1% to 2%) and treatment-related impotence occurs in <5% of patients. The risk of future prostate cancer is not affected by surgery for benign enlargement because the tissue removed is transitional tissue (the origin of most prostate cancers is the peripheral zone).

Minimally Invasive Techniques

Less invasive procedures for the treatment of lower urinary tract symptoms have proliferated. These

procedures have fewer side effects than those of surgery, can be conducted on an outpatient basis, and are less expensive.

The most commonly used procedure besides TURP is laser treatment of the prostate in which GreenLight laser is used to vaporize prostate tissue. Bleeding complications are reduced with laser treatment compared with electrocautery resection. Transurethral microwave thermotherapy and transurethral needle ablation have been advocated as an office-based procedure. However, these techniques are no longer used widely because of a relatively modest improvement in symptoms.

Malignant Diseases

Epidemiology

Carcinoma of the prostate is among the most common cancers in men in the United States. More than 95% of prostatic cancers are adenocarcinoma arising from the prostatic acinar structures. The incidence of prostate cancer increases with age and a familial pattern has been identified, with the disease more common in African Americans than in European Americans. A high-fat diet has been implicated as a contributing etiology in some studies and a pattern of autosomal dominant inheritance has been identified in some patients, especially those with an early age of onset.

Histologically, adenocarcinoma can be identified at autopsy in over 30% and 70% of men over the age of 50 and 80, respectively. Thus, there is a large discrepancy between histologic and clinically significant disease.

Clinical Presentation and Evaluation

Most men with early-stage prostate cancer have no disease-related symptoms. Prostate cancer and BPH may occur simultaneously, but there is no apparent causal relation. Obstructive voiding symptoms may be from BPH or, as the cancer enlarges, from malignant tissue. Patients with advanced disease may have weight loss, pelvic pain, ureteral obstruction, gross hematuria, or bone pain from distant metastasis.

Digital Rectal Examination

Digital rectal examination is an important method for early detection of prostate cancer. A normal prostate is smooth, symmetrical, and has a consistency similar to that of the muscles of the thenar eminence of the hand. Eighty percent of prostate cancers arise in the peripheral zone and, once they attain sufficient size, are palpable as an area of induration or nodularity within the substance of the prostate (Figure 29-3).

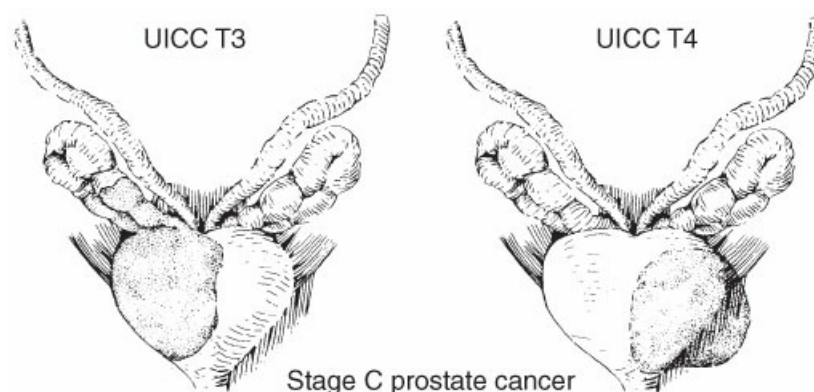

Figure 29-3 Schematic representation of a palpable prostate cancer with extension into the seminal vesicle (*left*)

and the levator ani muscle (*right*). Most prostate cancers arise in the peripheral zone and, once they attain sufficient size, are palpable by digital rectal examination as an area of induration or nodularity. (From Lawrence PF. *Essentials of Surgical Specialties*. 3rd ed. Philadelphia, PA: Lippincott Williams & Wilkins; 2007.)

For digital rectal examinations, patients are directed to lie in the knee–chest position or to stand while bending forward at the waist. A gloved and lubricated index finger is inserted into the rectum. The prostate gland is palpable beneath the anterior rectal wall (normal seminal vesicles are usually not palpable). The margins of the prostate should be distinct, and any areas of induration, nodularity, or asymmetry should be noted.

Prostate-Specific Antigen Testing

Prostate-specific antigen (PSA) is the cornerstone of prostate cancer screening. Since the wide spread implementation of PSA-based prostate cancer screening in the early 90s, deaths due to prostate cancer have decreased approximately 40%. For those at high risk, African Americans, and those with a family history of prostate cancer, screening should be considered at 40 years of age. In elderly patients and those with a life expectancy of <10 years, there may not be a significant benefit to prostate cancer screening. In fact, two large-scale clinical trials have demonstrated that an annual population-wide screening for prostate cancer (rather than just those at high risk) may not be beneficial. Notwithstanding this, many feel that screening should begin at age 55 years in all patients. Ultimately, the decision to screen for prostate cancer with PSA should be a **shared decision** between the patient and doctor.

PSA is a serine protease enzyme whose function is to cleave the proteins in the postejaculatory semen. Serum PSA is specific for the prostate but not prostate cancer because PSA is expressed by both benign and malignant prostatic epithelial cells. In normal conditions, PSA is secreted into the prostatic lumen. With any conditions that destroy the normal prostatic architecture, the cellular polarity is lost and PSA is secreted both into the prostatic lumen and the blood vessels. Thus, the PSA level may be elevated in men with prostatitis, BPH, prostate cancer, or any conditions that result in a dysregulation of cellular polarity.

PSA values differ somewhat, depending on the assay used. In general, a level <4.0 ng/mL is considered normal. However, prostate cancer is present in 20% to 25% of patients with “normal” PSA levels. A number of factors can be used to adjust PSA levels to increase specificity. The PSA level increases gradually with age, probably because of overall prostate enlargement. By age-adjusted PSA standards, a PSA level of 3.9 ng/mL is considered high for a man in the sixth decade of life, whereas a level >4.0 ng/mL is within the normal range for older men.

Serum PSA occurs in two dominant forms, one conjugated to α_1 -antichymotrypsin and the other unconjugated, or free. The relative proportion of the two forms can be used to improve the specificity of PSA testing. A greater proportion of free PSA is seen in men with a modest increase in PSA from BPH compared with those with prostate cancer. In general, a percent-free fraction of <20% to 25% is more commonly associated with prostate cancer than higher levels.

Transrectal Ultrasonography

The best imaging test for patients with suspected prostate cancer is TRUS, which can distinguish the zonal

anatomy of the prostate and accurately measure the prostate size. Prostatic cancers are typically located in the peripheral zone and classically have a hypoechoic pattern (Figure 29-4). However, because of its lack of sensitivity and specificity, TRUS is not used as a screening test. It is used to direct prostate biopsy in men with a palpable abnormality of the prostate or an abnormal PSA reading.

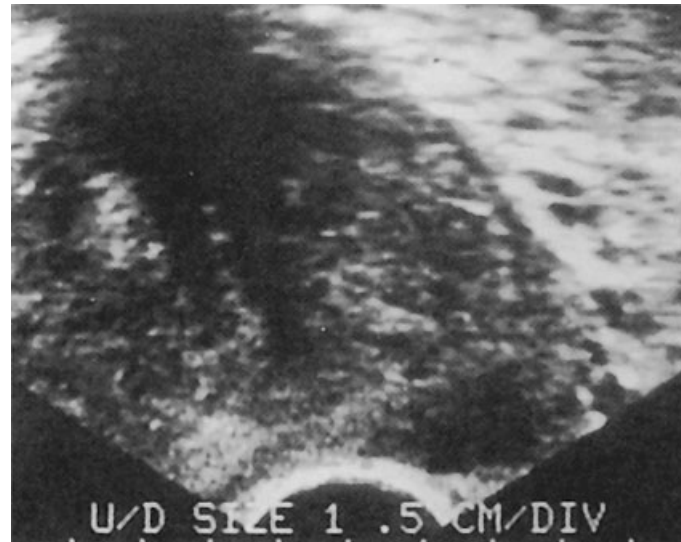

Figure 29-4 Transverse ultrasound image of the prostate showing a hypoechoic area in the peripheral zone and the left base, which is characteristic of prostate cancer. Ultrasound can help direct biopsies to specific areas of the prostate that may be suspicious for cancer. (From Lawrence PF. *Essentials of Surgical Specialties*. 3rd ed. Philadelphia, PA: Lippincott Williams & Wilkins; 2007.)

Magnetic Resonance Imaging

With recent advances in technology, magnetic resonance imaging (MRI) has been advocated by some investigators as a screening tool for patients considering prostate biopsy. To establish standards for MRI interpretation, the PI-RAD (Prostate Imaging—Reporting and Data System) scoring system has been adopted by most centers.

Prostate Biopsy

Obtaining a biopsy for the detection of prostate cancer is almost always performed via the transrectal route, although it can be accomplished through the perineum. Accurate needle placement is facilitated by TRUS but can also be performed with finger guidance. A spring-loaded automatic gun is used to obtain cores of tissue in a systematic fashion. Usually 10 to 14 cores are obtained. Patients are usually given a Fleet enema on the morning of the examination. In addition, premedication with a broad-spectrum antibiotic such as fluoroquinolones for 1 to 2 days after the biopsy is required.

Tumor Grade

The degree of differentiation of the tumor provides important prognostic information. Most often, the Gleason grading system is used. This system assigns a number (1 to 5) to the dominant grade and a secondary number to arrive at a Gleason sum or score. Gleason scores of 2 to 4 are usually considered well differentiated, 5 to 7 moderately differentiated, and 8 to 10 poorly differentiated. Prognosis is strongly linked to grade. Most

cancers found through early detection or screening programs are of an intermediate grade (i.e., Gleason 4 to 6). More recently, a new classification system that divides prostate cancer into five groups has been advocated.

Staging of Prostate Cancer

Staging of prostate cancer defines the local, regional, and distant extent of disease. The tumor-node-metastasis (TNM) system is the current standard that allows categorization of nonpalpable tumors detected because of PSA or ultrasound abnormalities. (For detailed information on the staging of prostate cancer, see the American Joint Committee on Cancer's *Cancer Staging Manual*, 8th edition. A summary of the stages can be found at <https://cancerstaging.org/references-tools/quickreferences/Documents/ProstateSmall.pdf>.)

The primary staging modality for local disease is digital rectal examination. TRUS is used primarily to direct biopsy and is of limited value for staging. Serum PSA levels correlate only roughly with disease extent. However, bone metastasis is quite uncommon in patients with a PSA <20 ng/mL. Radionuclide bone scanning is the most sensitive method for the detection of bone metastases (Figure 29-5). Prostate cancer, when metastatic, typically affects the axial skeleton and forms osteoblastic metastases on plain radiograph (Figure 29-6). Soft tissue metastasis may also occur but is unusual without concomitant bone metastasis.

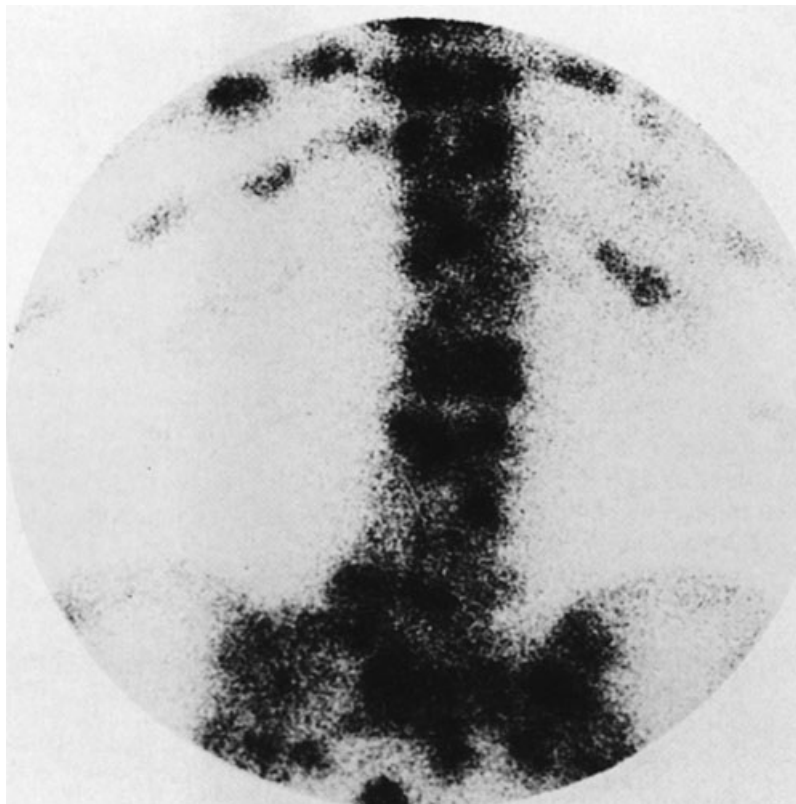

Figure 29-5 Radionuclide bone scan showing multiple areas of abnormal uptake in the pelvis and spine, typical of metastatic prostate cancer. (From Lawrence PF. *Essentials of Surgical Specialties*. 3rd ed. Philadelphia, PA: Lippincott Williams & Wilkins; 2007.)



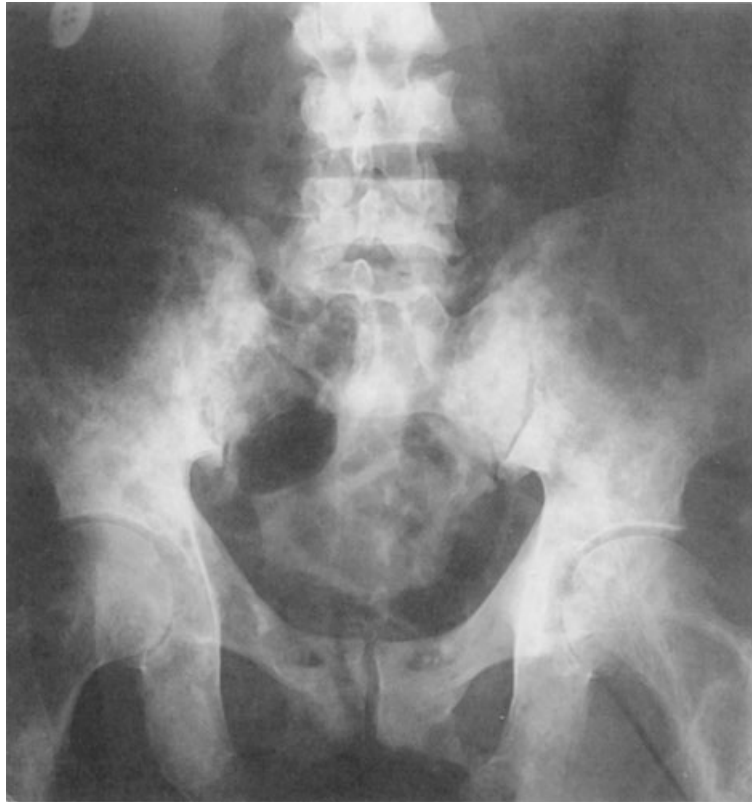

Figure 29-6 Radiograph of the pelvis showing characteristic osteoblastic metastases from prostate cancer. (From Lawrence PF. *Essentials of Surgical Specialties*. 3rd ed. Philadelphia, PA: Lippincott Williams & Wilkins; 2007.)

CT scanning may show enlarged lymph nodes in patients with high-volume or high-grade primary tumors. Lymph node dissection is performed simultaneously with radical prostatectomy. The anatomic limits of a staging lymph node dissection for prostate cancer are the bifurcation of the common iliac artery proximally, the circumflex iliac vein distally, the midportion of the external iliac artery laterally, and the bladder wall medially. The dissection is carried posteriorly to below the obturator nerve (Figure 29-7).

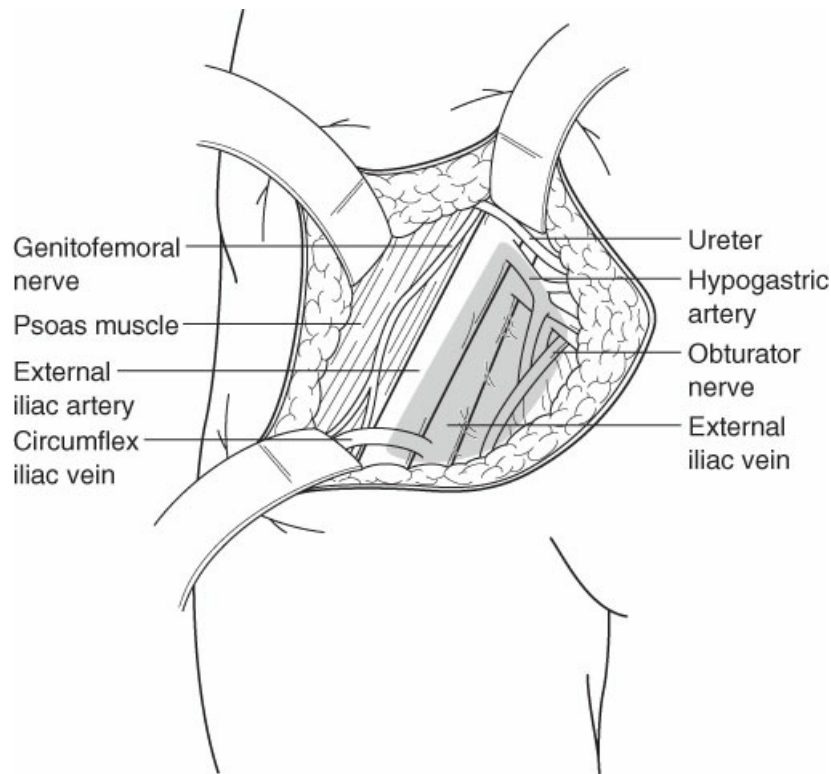

Figure 29-7 Anatomic boundaries of a staging pelvic lymph node dissection for prostate cancer. (From Lawrence PF. *Essentials of Surgical Specialties*. 3rd ed. Philadelphia, PA: Lippincott Williams & Wilkins; 2007.)

Treatment

Localized Disease

The optimal therapy for localized prostate cancer is uncertain and a point of continual controversy. For men with a life expectancy of <10 years, observation alone (i.e., “watchful waiting”) may be appropriate. In patients with a longer life expectancy, **active surveillance**, involving periodic PSA testing, digital rectal exams, and biopsy, is the preferred treatment for low-risk prostate cancer (Gleason score 6 or less). Active surveillance differs from watchful waiting in that with active surveillance the cancer is monitored closely and cured at a later date if/when it becomes more aggressive (stage or Gleason score progression). Surgical removal of the prostate (i.e., radical prostatectomy) and radiation therapy are the most commonly used treatments with the intent to cure in patients with longer life expectancies or more aggressive tumors. Ten-year survival rates are similar after external beam radiation or surgery, but valid comparisons are difficult and follow-up beyond 10 years is important. Brachytherapy using interstitial implantation of either iodine-125 or palladium-103 is also used for low- and intermediate-risk disease. Cryotherapy (i.e., freezing of the prostate) is being utilized in some centers, but results published to date indicate that this method is inferior to established treatments for intracapsular tumors.

Historically, radical prostatectomy is accomplished by a retropubic route. An incision is made from the umbilicus to the pubis. Usually, pelvic lymphadenectomy is performed. During radical retropubic prostatectomy, the entire prostate—including the prostatic capsule, the seminal vesicles, and the ampullary

portion of the vas deferens—is removed. After the prostate is removed, a direct anastomosis is performed between the reconstructed bladder neck and the urethra (Figure 29-8). In patients who are sexually active before therapy, potency can be retained in nearly two-thirds by preservation of the neurovascular bundle that lies immediately posterolateral to the prostate and urethra. In patients with negative surgical margins, a 15-year, disease-free survival rate of nearly 50% can be anticipated. In patients who have positive surgical margins or histologically positive lymph nodes, adjuvant radiation treatment or hormonal therapy may be used.

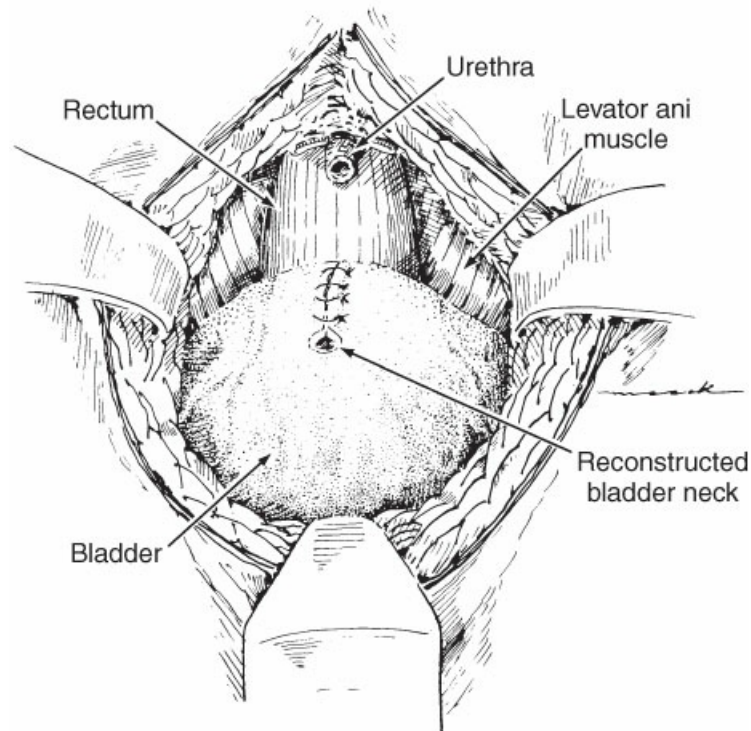

Figure 29-8 Radical retropubic prostatectomy. The surgical specimen has been removed and the bladder neck reconstructed. A direct anastomosis is performed with the stump of the urethra. (From Lawrence PF. *Essentials of Surgical Specialties*. 3rd ed. Philadelphia, PA: Lippincott Williams & Wilkins; 2007.)

A recent surgical advancement for prostate cancer is laparoscopy and robotic prostatectomy. These techniques remove the prostate using multiple small incisions. Currently, approximately 90% of prostatectomies are performed in this manner. Available data suggest that robotic and laparoscopic radical prostatectomies have the following advantages over the open surgery: (a) better cosmesis, (b) reduced risk of transfusion, (c) shorter time to recovery, and (d) earlier return to continence. Short-term results indicate that this technique is equivalent to open approach in controlling the cancer.

Serum PSA levels should decrease to an undetectable range after radical prostatectomy because all PSA-producing cells, both benign and malignant, are ideally removed. After radiation therapy, superior results are achieved in patients in whom the PSA level decreases to <1.0 ng/mL or, perhaps, 0.5 ng/mL. An increasing serum PSA is evidence of tumor recurrence, although other studies may not identify metastatic disease initially. There is controversy and uncertainty about when to initiate hormonal therapy in men with an increasing PSA level after treatment.

Metastatic Disease

Prostate cancer is initially an androgen-dependent disease. Therefore, the primary treatment for metastatic carcinoma of the prostate is deprivation of androgens from the cancer cells. Suppression of serum testosterone can be achieved by bilateral surgical orchiectomy or medical castration. Oral administration of estrogens effectively lowers serum testosterone, but is associated with cardiovascular side effects in up to 20% of patients. Estrogen therapy, common in the past, has been replaced by luteinizing hormone–releasing hormone (LHRH) analogs, which effectively suppress testosterone to the castrate range within 1 month of administration. LHRH analogs are associated with few serious side effects; however, they cause vasomotor hot flashes in approximately two-thirds of patients. Loss of libido and impotence are consequences of orchiectomy or LHRH administration.

Less than 10% of circulating androgens in men are of adrenal origin. The contribution of these androgens to the growth of prostate cancer is uncertain. Some studies have shown that antiandrogen can prolong the duration of response when used in conjunction with LHRH analogs or orchiectomy. However, other studies have shown conflicting results. The drug is administered orally and can cause some degree of gynecomastia and gastrointestinal side effects (usually diarrhea). Hepatotoxicity is seen occasionally.

The duration of response to hormonal therapy in patients with metastatic prostate cancer is usually 18 to 24 months. After that time, disease progression occurs. Second-line antiandrogen therapies (i.e., abiraterone, enzalutamide, and apalutamide) and taxol-based chemotherapy have been shown to be moderately effective in castration-resistant prostate cancer. Radiation can be effective for isolated sites of bone metastasis. In the PSA era, the median survival of patients with hormone-refractory prostate cancer is 53 months.

KIDNEYS

Anatomy

The kidneys are paired retroperitoneal organs that lie on either side of the vertebral column, opposite the 12th thoracic and the first through third lumbar vertebrae. They are bordered by the diaphragm posteriorly and superiorly, and by the psoas and quadratus lumborum muscles posteriorly. The right kidney is bordered by the right lobe of the liver anteriorly and superiorly and by the right colon inferiorly (Figure 29-9). The duodenum lies over the anteromedial portion of the right kidney. The left kidney lies adjacent to the spleen, with the left colon over its anterior lateral surface. The stomach borders the anterior surface of the upper pole, the jejunum overlies the anterior lower pole, and the tail of the pancreas overlies the hilum. Normally, the left kidney lies more cranially than the right one. The dimensions of the average kidney are approximately 11 cm in length, 6 cm in breadth, and 3 cm in anteroposterior thickness. The kidney typically weighs 150 g in the male and approximately 135 g in the female.

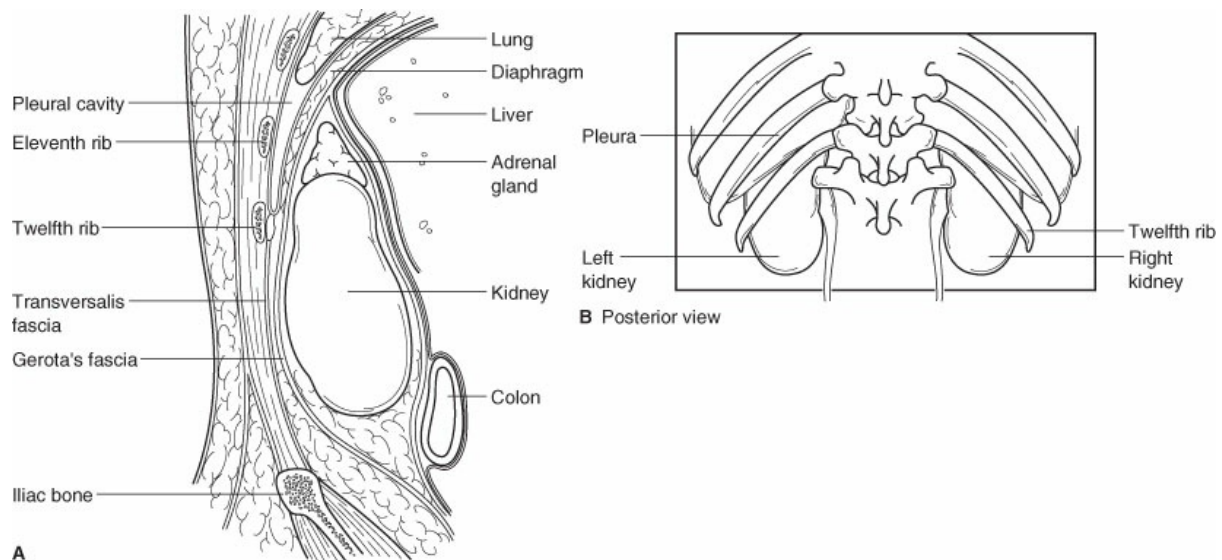

Figure 29-9 A and B, Anatomic relation of the pleural cavity and some intra-abdominal structures to the kidneys. (From Lawrence PF. *Essentials of Surgical Specialties*. 3rd ed. Philadelphia, PA: Lippincott Williams & Wilkins; 2007.)

The kidney is covered by a renal capsule composed of fibrous tissue that is closely applied to the renal cortical surface. At the hilum, this layer becomes continuous with the fibrous sheaths of the renal and great vessels. The capsule is easily stripped from the parenchyma. The layer of adipose connective tissue surrounding the kidney and its vessels, the perirenal fat, is thickest at the borders of the kidney. Surrounding the perirenal fat is a layer of fibroareolar connective tissue, the renal fascia (Gerota's). Superiorly, the fascial layers envelop the adrenal glands. Inferiorly, the layers remain separate and surround the ureters. Medially, the layers fuse and adhere to the renal vessels and kidney pelves, limiting extravasation of urine, blood, or purulence.

Physiology

A clear understanding of renal and acid–base physiology is the basis for the management of many urologic disorders. Examples include hyponatremia as a complication of fluid absorption during TURP (TURP syndrome), renal tubular acidosis, hyperchloremic metabolic acidosis after urinary diversion using intestinal segments, acute tubular necrosis after renal ischemia, and renal artery stenosis. A complete discussion of renal physiology should be reviewed in a physiology text.

Blood Supply

Twenty percent of cardiac output is directed to the kidneys. The renal vascular pedicle is anterior to the renal pelvis, entering at the hilum (Figure 29-10). Usually, a single renal artery supplies each kidney. Later, this artery divides into branches that supply the various kidney segments. Variation in number and configuration of the renal arteries is extremely common. In one study, 65% of kidneys examined had at least one aberrant vessel. Interruption of these end arteries may result in ischemia and infarction of that portion of the kidney. The potential long-term sequela of this type of injury is hypertension. Additionally, aberrant lower pole

arteries may be associated with congenital **ureteropelvic junction obstruction**.

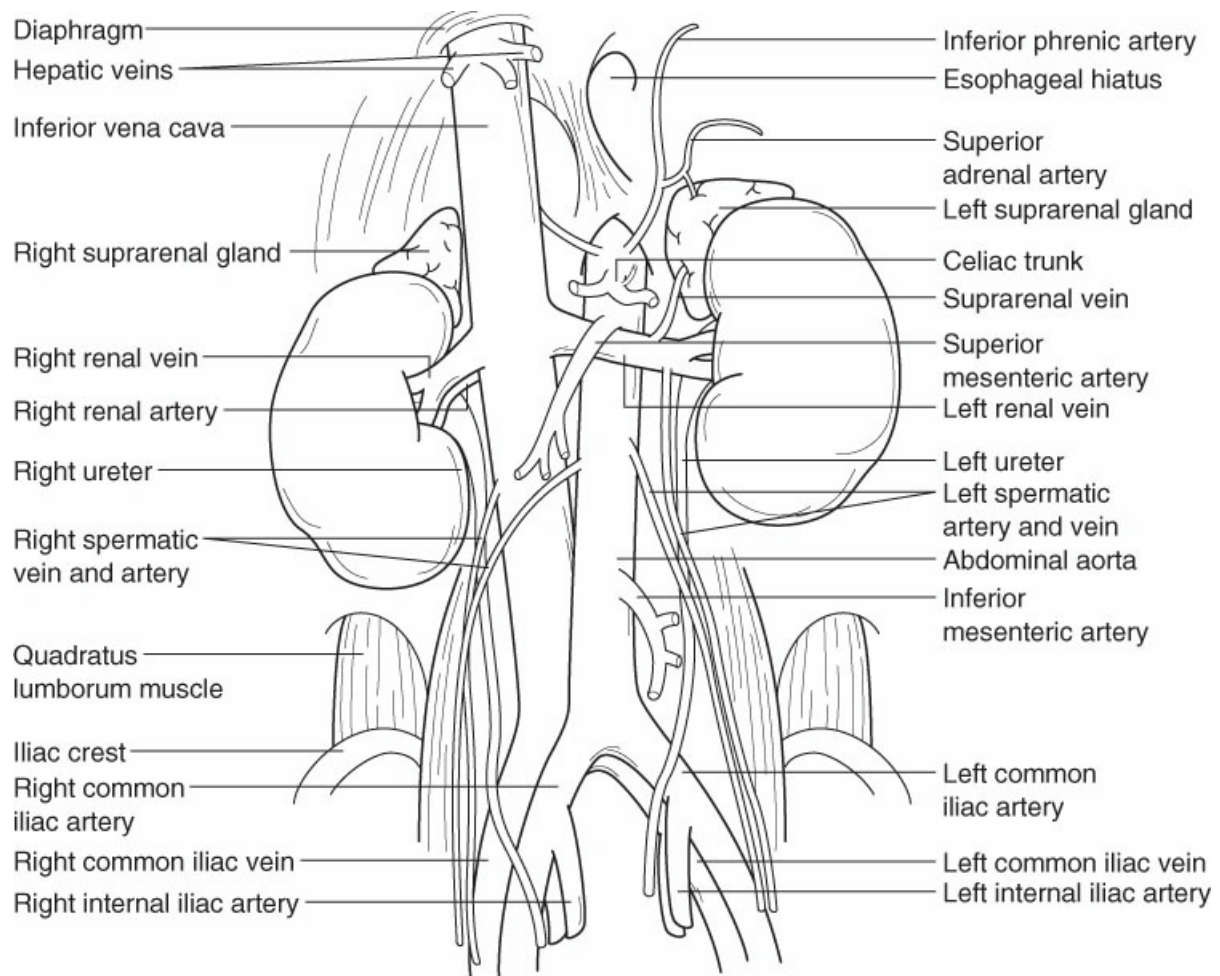

Figure 29-10 Blood supply to the kidneys. (From Lawrence PF. *Essentials of Surgical Specialties*. 3rd ed. Philadelphia, PA: Lippincott Williams & Wilkins; 2007.)

Trauma

Blunt trauma accounts for 70% to 80% of all renal injuries. It usually results from motor vehicle accidents or, less commonly, from accidental falls or contact sports. The mechanism of injury is forces of rapid deceleration or actual impact on the upper abdomen, flank, or back. Hematuria occurs in many patients. Associated injuries can include rib fractures, vertebral body and transverse process fractures, and flank contusions and abrasions. Retroperitoneal hematoma secondary to renal injury must be considered in patients who present in shock.

Evaluation

In the past, imaging was routinely performed when a renal injury was suspected on the basis of mechanism of injury, microhematuria, or gross hematuria. It has subsequently been shown that adults with microhematuria after blunt renal trauma but with no history of a major deceleration injury or hypotension do not necessarily need renal imaging. Children and patients with gross hematuria, hypotension, or a major deceleration injury require evaluation. A concern in children with rapid deceleration injury is an avulsion of the ureteropelvic

junction; urinalysis can be negative in this situation.

A trauma patient with a suspected renal injury can be hemodynamically stable or unstable. The evaluation of a stable patient with a suspected renal parenchymal injury includes a CT scan. Any renal injury noted is classified as shown in Figure 29-11. Minor contusions are the most common, and lacerations may be minor or major. In minor lacerations, the injury extends no further than the renal cortex, there is no urinary extravasation or large hematoma, and the capsule may remain intact. In major lacerations, there is a transcapsular rupture through the corticomedullary junction of the kidney and, often, associated urinary extravasation or a large perirenal hematoma.

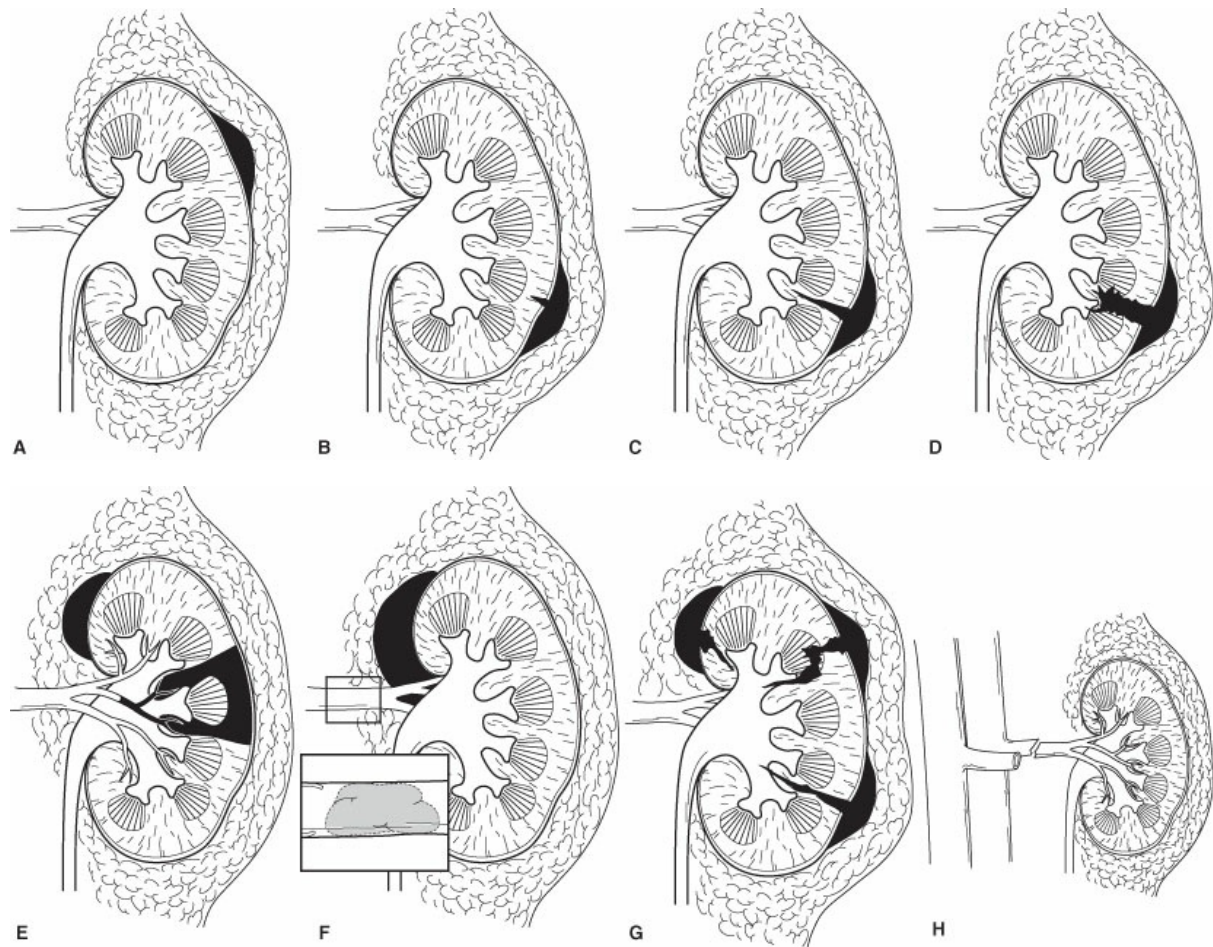

Figure 29-11 Grades of renal trauma. Grades I and II are considered minor. Grades III, IV, and V are considered major. **A**, Grade I trauma showing microscopic or gross hematuria. A contusion or a contained subcapsular hematoma is present. There is no parenchymal laceration. **B**, Grade II trauma showing a nonexpanding, confined perirenal hematoma or cortical laceration that is <1 cm deep. No urinary extravasation is present. **C**, Grade III trauma showing laceration of the parenchyma that extends <1 cm into the cortex. No urinary extravasation is present. **D**, Grade IV trauma showing laceration of the parenchyma that extends through the corticomedullary junction and into the collecting system. Laceration of a segmental vessel may also occur. **E**, Grade IV trauma showing thrombosis of a segmental renal artery. There is no laceration of the parenchyma, but there is ischemia of the corresponding parenchyma. **F**, Grade V trauma showing thrombosis of the main artery of the kidney. An intimal tear and a distal thrombosis are seen in the

*inset. G, Grade V trauma showing a kidney that is shattered because of multiple lacerations. H, Grade V trauma showing avulsion of the main artery or vein of the kidney. (Modified from Tanagho EA, McAninch JW, eds. *Smith's General Urology*. 13th ed. Norwalk, CT: Appleton & Lange; 1992.)*

An unstable patient should be taken to the operating room for an emergency laparotomy regardless of whether a renal injury is suspected. In this situation, renal imaging may be accomplished with a “one-shot” IVP. One protocol for this test involves administering an intravenous bolus of 2 mL/kg contrast, with a film taken 10 minutes later.

Treatment

In the stable patient who sustains blunt trauma, renal exploration is required only if the CT scan shows a major renal injury. There is no general agreement as to exactly what CT findings justify exploration. The trend is toward observation if the patient is hemodynamically stable. In the unstable patient who undergoes surgery, indications for renal exploration include an expanding or pulsatile retroperitoneal hematoma or a major abnormality on the IVP. The technical approach during renal exploration includes incision of the posterior peritoneum medial to the inferior mesenteric vein, anterior to the aorta, with isolation of the renal vessels before reflection of the colon and exploration of the kidney. This avoids exsanguinating hemorrhage.

The patient with penetrating trauma is managed similarly to the patient with blunt trauma. However, patients who have penetrating injuries more often require exploration, and the threshold to explore the kidney tends to be lower.

Congenital Disorders

Scores of congenital anomalies are found in the urinary tract. Some are symptomatic and discovered in children, others are asymptomatic and discovered serendipitously, and yet others do not become symptomatic until adulthood. Two common disorders that require intervention are horseshoe kidney and congenital obstruction of the urinary tract.

Horseshoe kidney occurs in 1:400 to 1:1,800 live births. It is the most common type of renal fusion anomaly and usually occurs at the lower pole. Symptoms are usually associated with obstruction or infection and include hematuria and vague abdominal discomfort. Diagnosis is usually made by CT or ultrasonography. When intervention is necessary, the renal isthmus connecting the kidneys is divided surgically (symphysiotomy). Revision of the ureteropelvic junction may need to accompany the symphysiotomy.

Congenital obstruction of the urinary tract occurs most often at the junction between the ureter and the renal pelvis, the ureteropelvic junction. The etiologic factors in this obstruction are myriad and complex and result in varying degrees of hydronephrosis. Bilateral involvement occurs in 10% to 40% of cases. An intrinsic obstruction caused by maldevelopment of the ureteropelvic junction is the likely cause of obstruction in children. In cases presenting in adulthood or late childhood, an aberrant vessel that crosses the ureteropelvic junction may also cause obstruction. The resulting stenosis or functional obstruction leads to hydronephrosis. Presenting signs and symptoms include palpable abdominal mass, intermittent pain, hematuria, urinary infection, fever, hypertension, and renal stones. Today, many cases of ureteropelvic junction obstruction are diagnosed by antenatal ultrasonography. Diagnosis is made by nuclear scan (Lasix renography). Surgical repair

of the obstruction is performed to prevent loss of renal function and recurrent urinary tract infections (UTIs).

Inflammatory Diseases

Pyelonephritis

Pyelonephritis is usually a clinical diagnosis. Patients present with fever, flank pain, UTI, and costovertebral angle tenderness on the side of the involved kidney. In 80% of cases, *E. coli* is the causative organism. Chronic pyelonephritis often leads to renal failure and is a common reason for renal transplantation. Findings on IVP, usually nonspecific, include diffuse renal enlargement with calyceal distortion. If the infection is uncomplicated, treatment is outpatient oral antibiotic therapy. When the patient has evidence of sepsis or significant compromise requiring hospitalization, intravenous antibiotics are administered. It is not uncommon for fever and flank pain to persist for several days. If symptoms persist for a longer period, it is reasonable to image the kidneys with a CT or ultrasound to exclude an abscess. If ureteral obstruction is suspected, renal imaging must be immediately obtained and any obstruction must be emergently relieved (e.g., obstructive pyelonephritis associated with an obstructing ureteral stone) with a ureteral stent or a percutaneous nephrostomy. Obstructive pyelonephritis is a urologic emergency because the infected urine proximal to the obstruction is similar to an abscess, but worse because the abscess is under pressure. These patients can become septic, and antibiotics alone do not represent adequate therapy. Removal of the stone is contraindicated as an initial treatment because stone manipulation can lead to worsening of the sepsis. When emergently treating obstructive pyelonephritis, the goal is to relieve the obstruction. Renal abscess usually requires percutaneous drainage in addition to antibiotics.

Emphysematous Pyelonephritis

Emphysematous pyelonephritis is a life-threatening infection in which bacteria, often *E. coli*, form gas in the renal parenchyma. The condition is associated with poorly controlled diabetes. Patients are usually septic and can deteriorate rapidly. A CT scan is diagnostic. Patients are managed with intravenous antibiotics, supportive measures, and an emergent nephrectomy. Percutaneous drainage of the affected area has been suggested as an alternative to nephrectomy. However, nephrectomy remains the standard treatment option.

Xanthogranulomatous Pyelonephritis

Xanthogranulomatous pyelonephritis (XGP) is another inflammatory disease of the kidney. Females are affected more often (75% of cases). Patients with XGP, a disease generally involving patients in the fifth to seventh decades of life, often have a history of failure to thrive and chronic UTI. The diagnosis can be difficult because the symptoms are usually nonspecific. There is often a delay in the diagnosis of XGP, and it is important for primary care physicians to consider this disease with the described presentation. When urine culture shows UTI, *E. coli* and *Proteus* species are the most common causes. Currently, the CT scan is the imaging test of choice to diagnose XGP. The lesions in the kidney, which may be quite large, are characterized by diffuse enlargement, central nephrolithiasis, and spherical areas surrounding the kidney in a hydronephrotic pattern. The affected kidney is usually nonfunctional. The treatment is usually a nephrectomy. The kidney can be adherent to adjacent structures, and the nephrectomy is frequently technically challenging.

Genitourinary Tuberculosis

Painless frequency, especially at night, is a common complaint in patients with genitourinary tuberculosis (TB). In a patient with sterile pyuria, TB should be suspected. A PPD skin test can help establish the diagnosis. A positive test does not necessarily indicate active disease. A definitive diagnosis is made by urine culture with isolation of *Mycobacterium tuberculosis*. Further tests include chest films and spine imaging. When genitourinary TB is diagnosed, an upper tract imaging with a CT or an IVP is mandatory. Findings may include calcifications at any point along the genitourinary tract, and extensive renal calcifications can be seen. Ureteral obstruction can occur secondary to stricture of the ureter. The management of genitourinary TB begins with antituberculosis drugs. Subsequent nephrectomy may be indicated in some cases where extensive renal destruction results in a nonfunctioning kidney. Ureteral stricture management options may include temporary internal stenting, corticosteroids, or ureteral reimplantation in distal ureteral strictures. Treatment depends on the location and length of the stricture and the response to medical management.

Neoplasms

Renal masses are classified as benign or malignant; malignant tumors are primary or metastatic. The most commonly encountered renal mass lesion is a simple cyst (70% of cases). Renal cell carcinoma is the most common primary neoplasm of the kidney and accounts for >85% of all primary renal cancers in adults. This chapter discusses only the most frequently encountered tumors.

Clinical Presentation and Evaluation

Patients with renal cancer often have painless hematuria, but the cancer is most frequently discovered with CT and ultrasounds as an incidental finding. Many texts refer to the classic triad (a complex of flank pain, abdominal mass, and hematuria) as characteristic of renal cancer. However, patients seldom have all three findings.

CT plays a prominent role in the workup of solid renal masses and may be valuable in characterizing some atypical cystic masses. Cystic lesions are often identified by IVP and confirmed by ultrasound. Arteriography, once a standard preoperative study, is recommended only in selected cases where the diagnosis is in doubt or aberrant vasculature is expected. If tumor invasion of the inferior vena cava is suspected, an MRI or inferior venacavogram is indicated to define the extent of involvement.

Benign Neoplasms

Most simple cystic lesions are asymptomatic and benign and require no intervention. However, some are complex (e.g., septations, wall thickening, or calcifications) and require further investigation to rule out malignancy. Benign simple renal cysts are usually asymptomatic. Simple cysts are found in as many as 33% of adults. A simple cyst noted on imaging (e.g., CT, ultrasound) is managed by observation. A complex cyst is usually considered cancerous until proven otherwise, and partial or radical nephrectomy may be indicated. A needle biopsy or cyst aspiration is usually of little value in most cases because a negative result may be a false negative and does not rule out malignancy. Benign solid tumors of the kidney are encountered occasionally. An **angiomyolipoma** is usually diagnosed by the characteristic appearance of fat within the lesion on CT scan. Fat is black on CT, and when fat is seen within a renal mass, angiomyolipoma is almost always the diagnosis.

Malignant Neoplasms

Renal Cell Carcinoma

Renal cell carcinoma (RCC), a tumor that usually arises from the proximal convoluted tubules, is by far the most common primary solid malignancy affecting the kidney. Although etiologic factors are not well delineated, nitrosamines and cigarette smoke carcinogens have been implicated. RCC has a 2:1 male-to-female preponderance. Typically unilateral, this lesion is spherical with a pseudocapsule of parenchyma and fibrosis. Five percent of RCC may be bilateral.

Although RCC is most commonly found incidentally, hematuria is the single most common sign, occurring in 29% to 60% of reported cases. Flank pain and palpable flank mass occur next most often, but the classic triad of hematuria, flank pain, and a palpable abdominal mass are reported in only 4% to 17% of cases. Other common signs and symptoms are fever, anemia, and elevated sedimentation rate. Although serum lactate dehydrogenase and alkaline phosphatase may be elevated, there are no reliable tumor markers for RCC. Renal cell cancers may present only with nonspecific symptoms such as weight loss, fever, or weakness.

In later stages, this tumor invades the renal vein and vena cava and may even extend into the right atrium. A staging system such as the TNM system is used to determine the extent of the primary lesion, the involvement of contiguous structures, the extent of vascular involvement, and whether the tumor has metastasized. (For detailed information on the staging of kidney cancer, see the American Joint Committee on Cancer's *Cancer Staging Manual*, 8th edition. A summary of the stages can be found at <https://www.cancer.org/cancer/kidney-cancer/detection-diagnosis-staging/staging.html>.)

RCC metastasizes most often to lungs, bone, and brain, in that order. Metastatic lesions may appear in both the ipsilateral and contralateral kidney, and late metastasis may occur to the liver. Five-year survival rates for stages I and II are 80% to 90%, and for stages III and IV are 40% to 60%.

Treatment for localized RCC is radical or partial nephrectomy (Figure 29-12). Partial nephrectomy is the preferred option for small tumors, even in the presence of a normal contralateral kidney. As with radical prostatectomy, laparoscopy has significantly reduced the perioperative and postoperative morbidity associated with the traditional open approach. Preoperative evaluation should include a chest radiograph and liver function tests. A bone scan is required in the presence of bone pain or elevated alkaline phosphatase. The kidney, perinephric fat, Gerota's fascia, ipsilateral adrenal gland, and ipsilateral regional lymph nodes are removed during a radical nephrectomy. The renal vessels should be controlled before manipulation and dissection. In cases of vena cava involvement, the incision may need to be extended or a median sternotomy performed for adequate exposure. The vena cava, which is controlled superiorly and inferiorly, may need to be incised to remove a tumor thrombus. The lumbar and contralateral renal veins must be controlled as well. Postoperative complications include bleeding, retroperitoneal abscess, ileus, and wound infection, as well as recognized complications of abdominal surgery (e.g., pulmonary embolism).

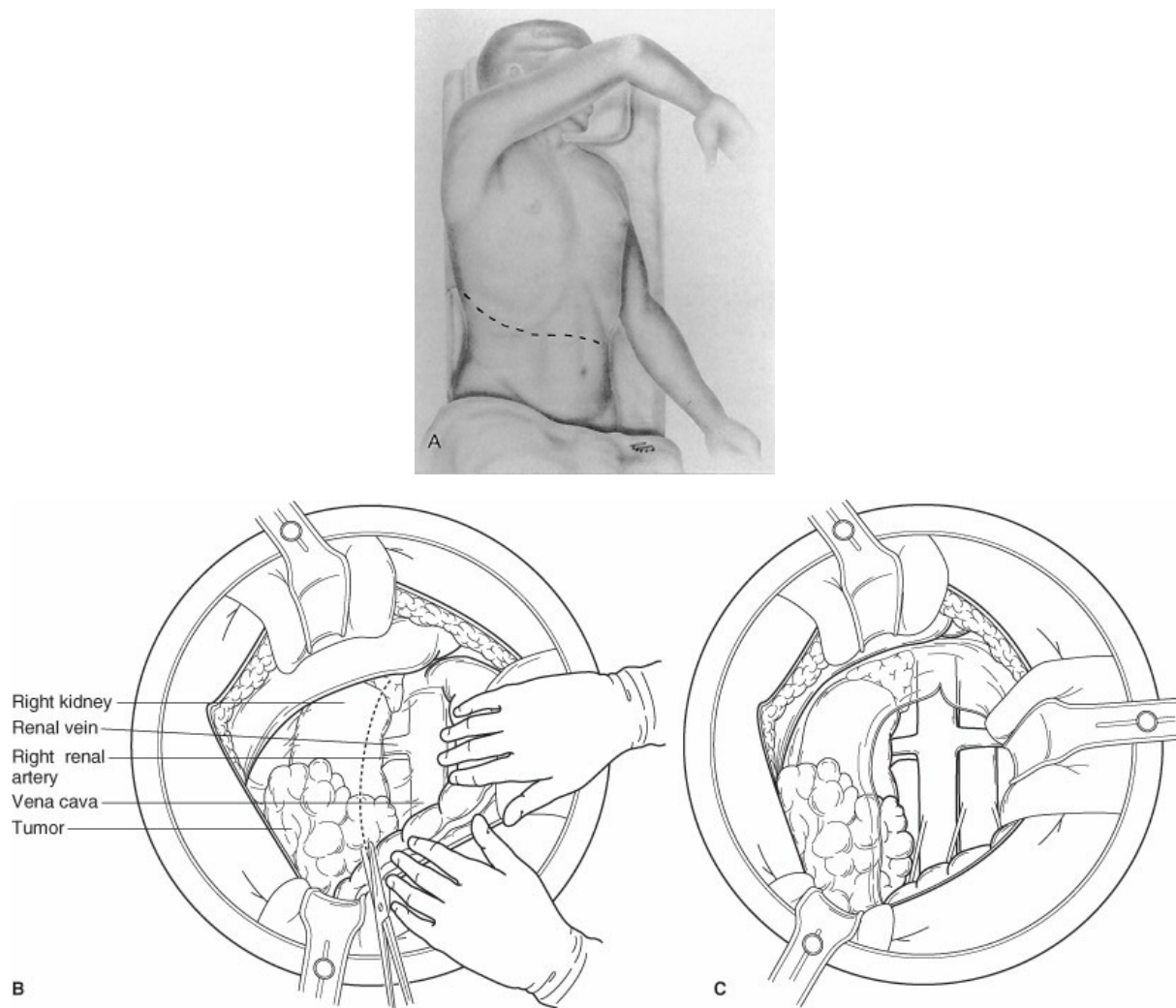

Figure 29-12 A, Eleventh rib surgical approach for radical nephrectomy. B, Right kidney, renal artery, and tumor identified. C, Line of incision in retroperitoneum to expose right kidney. (From Lawrence PF. *Essentials of Surgical Specialties*. 3rd ed. Philadelphia, PA: Lippincott Williams & Wilkins; 2007.)

Transitional Cell Carcinoma

Transitional cell carcinoma of the renal pelvis may present as a renal mass or a filling defect on CT. Urine cytology may be negative, but usually shows abnormal cells. Ureteroscopy is usually necessary to visualize or biopsy suspicious lesions for definitive diagnosis. Many upper urinary tract lesions seed the lower urinary tract, making upper tract evaluation paramount when transitional cell carcinoma is found in the lower tract. Treatment is nephroureterectomy, with removal of a cuff of bladder at the ureteral orifice because of the high incidence of ipsilateral ureteral orifice and bladder involvement.

Urinary Stone Disease

Urinary tract calculi represent a significant cause for morbidity in the United States. More than 500,000 people are affected yearly, with men affected more often than women, and the 30- to 50-year age group having the highest incidence. The majority of urinary stones are composed of calcium oxalate.

Risk factors are associated with specific types of stone formation. Factors that lead to the formation of

calcium stones include underlying metabolic disorders (e.g., renal tubular acidosis, hyperparathyroidism). Other risk factors include poor hydration, immobilization, and a family history of renal stones. Risk factors for uric acid stones include a high dietary intake of purines, a history of gout, poor hydration, and hyperuricosuria. Cystine stones are usually seen in families with a history of cystinuria, an inherited disorder affecting the renal reabsorption of four amino acids including cysteine. Cysteine, ornithine, lysine, and arginine are the four involved amino acids. Cystine stones represent a true inherited disorder, in which the renal tubules do not transport four amino acids. These patients develop stones early in life. Struvite (magnesium ammonium phosphate) stones (infection stones) develop in patients with chronic UTIs. Patients with chronically indwelling catheters are at particular risk for the development of these stones. When these stones grow to occupy the entire collecting system, they are termed **staghorn** stones.

A number of theories have been proposed to describe the mechanism of calcium stone formation. A widely accepted theory proposes that urine becomes supersaturated with calcium oxalate. Normal urine contains substances that inhibit crystallization. If an individual has an inadequate amount of one or more inhibitors, or an inhibitor does not function properly, spontaneous crystallization follows. Moreover, if there is a high calcium concentration in the urine through increased calcium absorption from the intestine, or increased excretion (renal leak), crystallization is promoted. These crystals either are passed harmlessly through the kidney into the ureter or become lodged in the collecting system. Once they lodge, the crystals develop rapidly, forming a stone. If the stone obstructs the ureteropelvic junction or ureter, hydronephrosis can result.

Clinical Presentation and Evaluation

Urinary tract stones are usually diagnosed in the emergency room. Renal colic is the presenting symptom in most patients with symptomatic stones. It is described as an intermittent pain in the flank often radiating to the groin, accompanied by nausea and vomiting. The pain can be acute and so severe that even large doses of narcotics cannot completely control it. The cause of the pain is usually not the stone itself, but the obstruction caused as the stone passes along the ureter. Actual passage of the stone through the urethra is relatively uneventful.

Emergency room evaluation always includes urinalysis. Microhematuria is commonly associated with stone disease. The diagnosis of stone disease requires an imaging study. The optimal study used to image the upper urinary tract for stones is noncontrast CT. A uric acid stone is lucent on a plain film, but is bright white on a noncontrast CT. A renal ultrasound is noninvasive but lacks the anatomic accuracy of a CT, especially along the ureters, and does not provide functional information. IVP, commonly used in the past, is another study used to diagnose urinary stones.

The elective metabolic workup for renal stones is usually obtained in children with stones and patients with recurrent stones, but may be obtained in any patient with stones. This evaluation is obtained after passage of the stone, when the patient is on a regular diet. There is no standard metabolic evaluation. Some urologists obtain a more comprehensive evaluation initially, whereas others obtain screening laboratory data and obtain further testing if the initial studies are abnormal. Laboratory testing includes determining values for serum calcium, parathyroid hormone, electrolytes, urine pH, and 24-hour urine collections to measure calcium and other electrolyte concentrations.

Treatment

Treatment of urinary calculi depends on the size, location, and composition of the stones. Obstructive pyelonephritis is one situation that deserves particular attention. This condition occurs when a patient has an obstructing stone associated with infection of the affected upper urinary tract, causing “pus under pressure”; it is a true urologic emergency. Patients come to the emergency room with flank pain, fever, and infected urine. This is similar to the presentation of a patient with pyelonephritis not associated with stone disease. In this setting, it is important to rule out obstructive pyelonephritis by imaging the kidney. When a patient has obstructing pyelonephritis, antibiotics alone do not effectively treat the problem. The treatment must include relief of the obstruction, with emergency placement of an internal stent (placed cystoscopically) or a percutaneous nephrostomy. No attempt is made to manipulate or remove the stone because manipulation can lead to septic complications. The goal of emergency intervention is a prompt drainage.

Ureteral stones <5 mm usually pass spontaneously. Larger ureteral stones usually do not pass without urologic intervention. When intervention is indicated for ureteral stones, treatment may involve stent placement alone because a stent in the ureter can lead to passive dilation of the ureter and subsequent stone passage. Another option is flexible or rigid ureteroscopy with stone fragmentation and extraction. When ureteral stones are approached endoscopically and require fragmentation before removal, the Holmium laser is the most commonly used technology.

Selected ureteral stones can be managed with **extracorporeal shock wave lithotripsy** to fragment the stones into pieces small enough to pass spontaneously. The technology involves transmission of a focused shock wave from outside the body to the calculus. A high-voltage underwater spark gap initiates the shock wave. The gap or discharge, occurring in approximately 1 μ s, results in vaporization of the fluid surrounding the arc, developing a plasma-like state. This explosive vaporization of fluid propagates a high-energy shock wave, which is focused by surrounding the spark gap with a semi-ellipsoid, allowing concentration of the energy at a second focal point, F₂ (Figure 29-13). By placing the calculus at this second focal point, the destructive energy is transmitted to the stone, causing it to fragment.

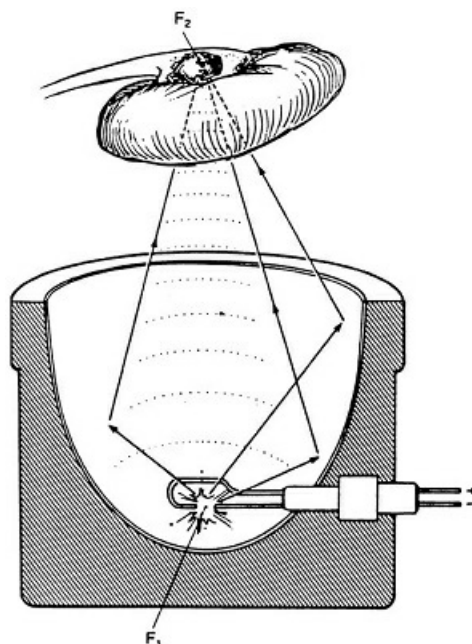

Figure 29-13 Spark gap electrode and semi-ellipsoid for focusing shock waves. The electrode is placed at the first focus inside the ellipsoid with the stone placed at the second focus. (From Lawrence PF. *Essentials of Surgical Specialties*. 3rd ed. Philadelphia, PA: Lippincott Williams & Wilkins; 2007.)

Management of stones in the collecting system is usually accomplished with extracorporeal shock wave lithotripsy. Alternatively, percutaneous removal is an option, especially when there is a large stone burden. Unlike calcium stones, uric acid stones can be treated medically because they dissolve when the pH is increased. The treatment of uric acid stones, therefore, consists of urinary alkalization and increased fluid intake. Open surgery, commonly performed in the past, is rarely indicated today.

THE URETERS

Anatomy

The ureters are the conduits for urine between the kidneys and the bladder. Each ureter enters the bladder posterolaterally on its inferior portion and courses obliquely for 1.5 cm through the bladder wall. For half that distance, the ureter traverses the muscularis; for the other half, it is submucosal. The lower portion of the ureter is anchored and supported by special fibromuscular tissue called Waldeyer's sheath. The normal anatomy of the ureter allows free efflux of urine into the bladder but prevents reflux. This one-way flow depends on the complex relation between the ureteral muscle, the bladder base, and the ureteral route through the bladder wall. In its upper portions, the ureteral muscle has an irregular helical pattern. Near the bladder and in its intramural portion, the muscle fibers run parallel to the lumen. Peristalsis of the ureteral wall propels urine toward the bladder. As the contraction approaches the bladder, the longitudinal fiber arrangement causes the intramural ureteral lumen to open and shorten, allowing urine to enter. When a ureteral contraction is not present, increasing bladder pressure compresses the submucosal ureteral lumen against the underlying bladder muscle and prevents reflux (Figure 29-14).

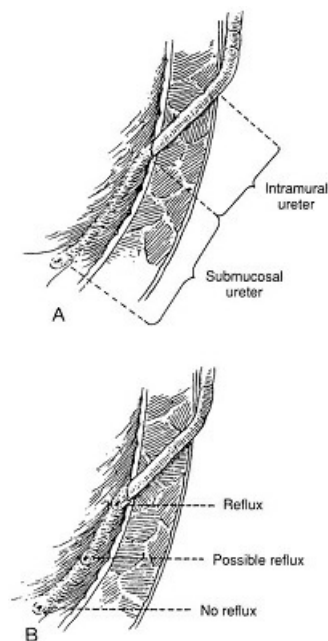

Figure 29-14 **A**, Normal ureterovesical junction. **B**, Refluxing ureterovesical junction and ureterovesical junction showing inadequate submucosal tunnels. (From Lawrence PF. *Essentials of Surgical Specialties*. 3rd ed. Philadelphia, PA: Lippincott Williams & Wilkins; 2007.)

Ureteral Obstruction

Ureteral obstruction can be caused primarily by diseases directly involving the ureters, including stones, extrinsic masses (e.g., tumors of the colon), gynecologic malignancy, vascular aneurysm, inflammatory disease of the colon, and retroperitoneal fibrosis. Both CT and IVP are excellent tests to diagnose ureteral obstruction because it provides both anatomic and functional information. Treatment depends on the underlying etiology. In patients with nonurologic malignancy causing ureteral obstruction, treatment is influenced by the overall prognosis. Initial management usually includes stenting of the ureter.

Ureteral obstruction can also be secondary to other diseases. When there is bladder outlet obstruction secondary to BPH, prostate cancer, urethral stricture, or other lower tract pathology, the effects are transmitted to the upper tracts. Ultrasound findings often include bilateral hydronephrosis with bilateral hydroureter along the entire length of both ureters. The patient should initially be managed with bladder catheterization.

Iatrogenic Injuries to the Ureters

Iatrogenic injury to the ureters can occur during general, vascular, and gynecologic surgery. Diverticulitis, aortic or iliac artery aneurysms, and ovarian or uterine tumors often exist in close proximity to the distal third of the ureter. The ureters are occasionally injured inadvertently during surgery for a large pelvic mass. Ureteral stents may be temporarily placed through the bladder before surgery to help with intraoperative identification of the ureters when the risk of injury is high. A ureteral injury can often be repaired with a primary end-to-end anastomosis and then stented. When the injury occurs to the distal ureter, a ureteral reimplantation is the preferred repair. If a ureter is injured in a contaminated surgical field, however, proximal urinary diversion with percutaneous nephrostomy or open nephrostomy becomes necessary. If the ureter is injured during repair of an intra-abdominal aortic aneurysm, the ureter is often repaired primarily and then wrapped with omentum.

THE BLADDER

Anatomy

The bladder is a hollow muscular organ that functions to **store urine** and then **evacuate** it. When empty, the bladder lies just behind the pubic symphysis. As it fills, its superior portion protrudes into the peritoneal cavity and can often be palpated suprapubically. It is lined with transitional epithelium that lies on a loose, elastic connective tissue bed, the lamina propria. The muscle of the body of the bladder, the detrusor, is composed of interlacing smooth muscle bundles with no distinct layers. An exception is the trigone, a triangular area that lies between the ureteral orifices and the urethral opening. In this area, the muscle wall has two layers, a superficial one fusing with the ureteral musculature and a deeper one indistinguishable from the detrusor. Although only the superior most portion of the bladder is covered with peritoneum, the entire bladder is

covered with the loose fascia of the pelvic cavity. The bladder is firmly attached to the posterior aspect of the pubic bone by condensations of this fascia, called the “puboprostatic ligaments” in males and the “pubovesical ligaments” in females. The median umbilical ligament, the fibrotic remnant of the urachus, attaches the bladder to the anterior abdominal wall. Condensation of the pelvic fascia in the dorsolateral aspect of the bladder also serves as an anchor and neurovascular conduit. Blood is supplied by the superior, middle, and inferior vesical arteries, branches of the hypogastric artery. In females, blood is also supplied by the vaginal and uterine arteries. The bladder is surrounded by a rich plexus of veins that drains into the hypogastric veins. Bladder lymphatics drain to the external iliac, hypogastric, common iliac, and sacral lymph nodes.

Evaluation

Endoscopic Evaluation: Cystourethroscopy

The bladder and urethra are evaluated endoscopically by flexible and rigid cystoscopes. These contain an optical fiber–lens system for visualization, fibers to carry illumination and ports for instruments, catheters, and irrigation fluid. The rigid cystoscope consists of a telescope, a bridge, and a sheath available in various sizes, with input and output ports for irrigation. The bridge, forming a watertight connection between the sheath and telescope, may have one or two ports for the introduction of tools, catheters, or electrodes. The telescopes vary in viewing angles from 0° (straight ahead) to 120° (retro view). Flexible cystoscopes have a maneuverable tip for examining the bladder.

A systematic survey is used during **cystoscopy** to avoid oversights. The entire bladder mucosa is examined for mucosal irregularities, tumors, lesions, or unusual vascularity. Trabeculation (i.e., the formation of bands of muscle tissue) of the bladder wall, cellule formation (i.e., the formation of small diverticula that have not yet protruded beyond the bladder wall), and diverticula are noted. Ureteral orifices are checked for position and configuration. Ureteral urine, as it effluxes into the bladder, can be observed for color to rule out blood coming from either ureteral orifice. In addition, the bladder neck is evaluated for contracture, the prostatic fossa is checked for mucosal lesions and anatomic occlusion from prostatic tissue, and the urethra is examined for stricture formation, mucosal lesions, and tumors. Retrograde pyelography can be performed through the cystoscope by inserting a catheter into the ureteral orifice and injecting radiographic contrast to evaluate ureteral and renal pelvic anatomy. Although cystoscopy provides information concerning the anatomy of the lower urinary tract, its ability to assess lower urinary tract function is extremely limited.

Urodynamic Evaluation

Urodynamics is a collection of studies used to evaluate the reservoir and micturition function of the lower urinary tract. Urodynamic tests include PVR urine volume, cystometrogram (CMG), urinary flow rate (**uroflow test**), urethral pressure profile, sphincter electromyography (EMG), and fluoroscopic cystography. The PVR is the volume of urine that remains in the bladder after voiding. One way to measure the PVR is to catheterize the bladder immediately after voiding and record the output. Ultrasound is a less invasive but less precise test that also can be used to measure the PVR. Normal individuals void to completion; significant residual urine occurs with bladder outlet obstruction, cystocele, and neurogenic bladders. The CMG evaluates intravesical pressures during filling and voiding. The CMG measures bladder sensation, capacity, compliance, and voiding pressures; it can also detect premature detrusor contractions. The normal bladder should fill to a

capacity of 350 to 500 mL without a significant increase in pressure or detrusor contraction. The first sensation of needing to void occurs around 150 to 250 mL of filling, and definite fullness is sensed at 350 to 450 mL.

Urinary flow rate measures the rate of urine flow from the urethra. Normally, flow rates occur around a tight, bell-shaped curve. Men have a peak flow rate of 20 to 25 mL/second and women 20 to 30 mL/second. Low flow rates indicate either bladder outlet obstruction or poor detrusor function. Urethral pressure recordings measure intraluminal pressures of the urethra. EMG is used to evaluate sphincter activity. Normally, sphincter EMG activity increases with filling and decreases just before voiding. Fluoroscopic cystoscopy visualizes the bladder neck and sphincter and can be used to detect cystocele, descensus (bladder prolapse), and reflux.

Congenital Anomalies

Vesicoureteral Reflux

Primary vesicoureteral reflux (VUR) is the result of an abnormally short intramural ureteral tunnel. Developmentally, this is thought to be due to a laterally placed origin of the ureteral bud from the fetal bladder. This anomaly results in very short tunnel through the bladder wall and compromises the natural result of bladder distension that compresses the intramural ureter. Such anatomy allows potentially infected urine to reflux up the ureter, resulting in kidney damage. The ensuing inflammatory reaction causes permanent tubular damage and loss of renal function.

The degree of reflux can be graded to correlate with the possibility of spontaneous resolution or renal damage (Figure 29-15). Lower grades of reflux (grades I and II) usually resolve as a child grows and the ureterovesical junction matures. Because higher grades of reflux are less likely to resolve spontaneously and present an increased risk of renal damage, surgical correction is often necessary. Secondary reflux can occur after resection of the ureteral orifice during removal of an overlying tumor, after ureteral meatotomy to aid in stone removal, after kidney transplantation, or after dilation of the intramural ureter for ureteroscopy. Occasionally, secondary reflux may require operative intervention. During episodes of cystitis, marginally competent ureteral orifices may reflux, but this transient reflux usually subsides after resolution of the bladder inflammation.

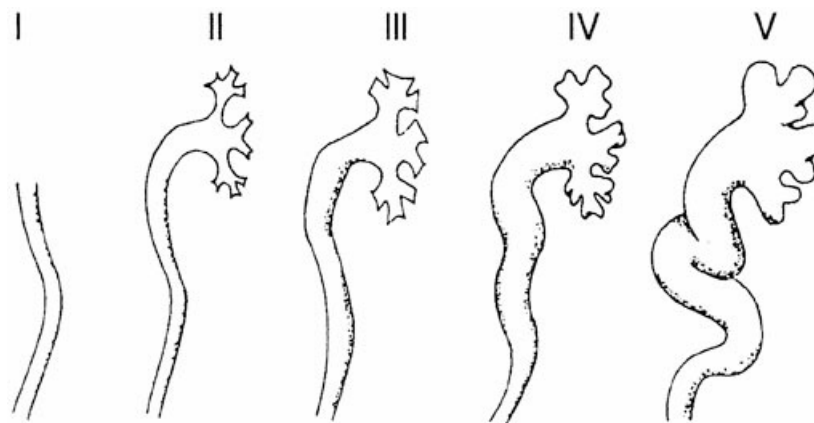

Figure 29-15 Grading of reflux based on findings on voiding cystourethrogram. (From Lawrence PF. *Essentials*

Clinical Evaluation

VUR is most often discovered during the investigation for UTI. In children, the prevalence of VUR is inversely proportional to age; it is associated with 29% to 50% of children evaluated for UTI. The voiding cystourethrogram (VCUG) is the primary diagnostic test for reflux. The bladder is filled with contrast and visualized fluoroscopically to detect reflux as the bladder fills and voids. The VCUG may be performed as soon as the urine has been sterilized after an acute infection. This study also can be performed with a radioisotope (radionuclide cystogram), which allows a smaller total dose of radiation and can detect smaller degrees of reflux. However, the anatomic detail is inferior to that obtained with a fluoroscopic VCUG. Renal ultrasound and IVP detect upper tract dilatation but cannot alone diagnose reflux. Cystoscopy is not indicated routinely in children with reflux. However, it may be useful if there is suspicion of an associated anatomic abnormality (e.g., an ectopic ureter).

Treatment

The therapeutic goal in VUR is prevention of UTIs and renal damage. In children with reflux but without dilated ureters (i.e., grade I or II reflux), reflux disappears in 20% to 30% of cases every 2 years, with 80% resolving eventually. Continual low-dose antibacterial agents can be used prophylactically to prevent UTI. However, the benefit of prophylactic antibiotic therapy on preserving renal function has been questioned. Notwithstanding, the child should have a careful follow-up and urine culture every few months, with each febrile illness, and with urinary symptoms. A VCUG or radionuclide cystogram should be performed yearly, as well as a renal ultrasound to detect hydronephrosis or upper tract scarring. If there is suspected new renal scarring, a radionuclide **renal scan** is more sensitive than ultrasound. Serum creatinine, blood urea nitrogen, height, weight, and blood pressure should also be checked yearly.

Surgical repair is undertaken in patients who have severe reflux or in those who fail medical management, either by poor compliance, repeated UTIs despite prophylaxis, or by loss of renal function. The goals of ureteral reimplantation include lengthening the intramural portion of the ureter four to five times its diameter, immobilizing the ureteral meatus by anchoring it to the underlying detrusor, and supporting the intramural ureter with the firm underlying bladder wall. In cases with severe reflux and marked ureteral dilation, the ureter may require plication or tapering before reimplantation.

An endoscopic therapy for reflux is the transurethral injection of dextranomer/hyaluronic acid copolymer (Deflux) into the bladder wall just within the ureteral orifice. This is an outpatient procedure done under general anesthesia and generally takes <30 minutes. Early results for grade 2 to 4 reflux show that between 70% and 91% of patients are cured after a single injection. Although this therapy may be emerging as a “middle ground” between antibiotic prophylaxis and open surgery, long-term data are lacking. Another mode of therapy for reflux is the transurethral injection of collagen or Teflon into the bladder wall just below the ureteral orifice. This method is effective in milder forms of reflux or after failed reimplantations. With these endoscopic interventions, concern exists regarding migration of particles to distant sites, such as the brain, lungs, and lymph nodes.

Several techniques are used to perform a ureteroneocystostomy, allowing the operation to be tailored to fit the patient's needs and anatomy. Ureteral advancement procedures (e.g., Glenn-Anderson technique) can be

applied when the ureteral meatus is high and lateral enough to allow creation of a tunnel of adequate length without placing the new meatus too close to the bladder neck. The ureteral meatus is approached transvesically and the surrounding mucosa circumscribed. A stent is placed up the ureter and sutured to the mucosa next to the meatus (Figure 29-16). The Cohen procedure is a cross-trigonal tunneling of the ureter that can be used when there is insufficient space between the ureteral hiatus and the bladder neck (Figure 29-17). The Politano-Leadbetter technique is often used when reoperation is required. Although originally a transvesical procedure, it is now most often approached as a combined transvesical and extravesical procedure, in which the ureter is completely mobilized from the bladder. The submucosal tunnel is lengthened by creating a new hiatus superolaterally. The old hiatus is closed, and the new orifice is created nearer the bladder neck. The ureter is then brought through the new hiatus and passed submucosally to the new orifice and secured there (Figure 29-18). Ureteral reimplantations can also be done laparoscopically, with results similar to those with open surgery.

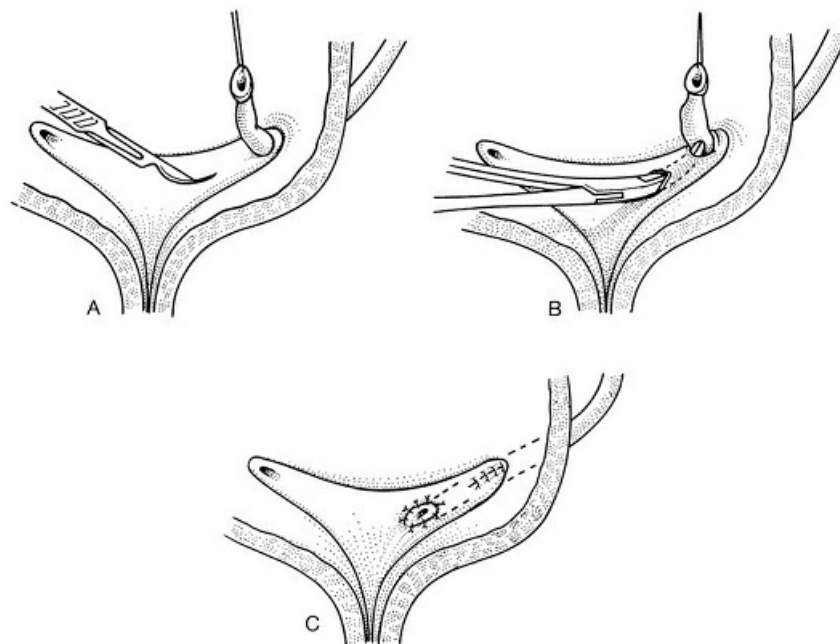

Figure 29-16 Glenn-Anderson technique. A, Ureter has been mobilized and the new site for the meatus is incised. B, Ureter is brought through a new, longer submucosal tunnel to the new meatus site. C, Completed procedure showing the longer submucosal tunnel. (From Lawrence PF. *Essentials of Surgical Specialties*. 3rd ed. Philadelphia, PA: Lippincott Williams & Wilkins; 2007.)

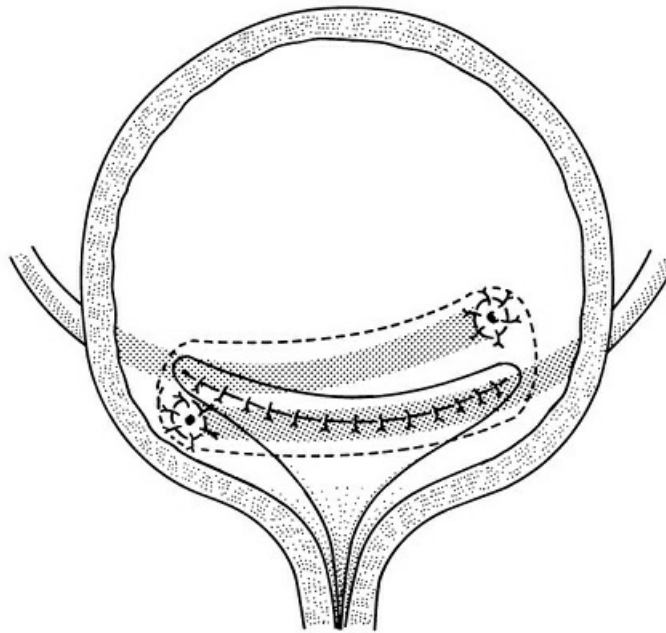

Figure 29-17 Cohen procedure. Cross-trigonal ureteral advancement (bilateral reimplantations using this technique are shown). (From Lawrence PF. *Essentials of Surgical Specialties*. 3rd ed. Philadelphia, PA: Lippincott Williams & Wilkins; 2007.)

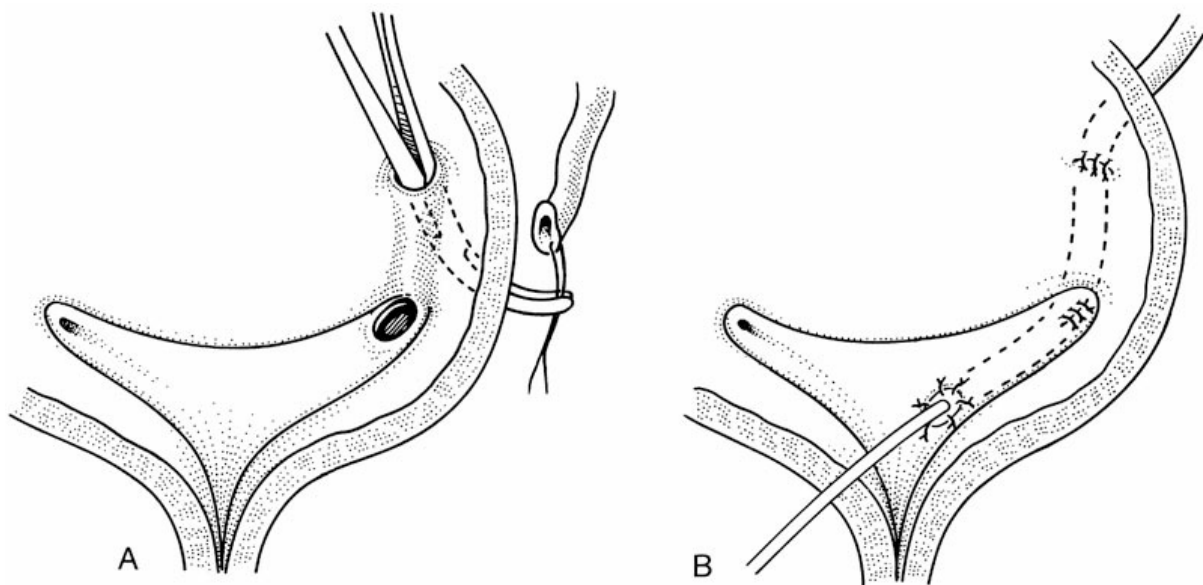

Figure 29-18 Politano-Leadbetter procedure. A, The ureter has been dissected completely and a new hiatus made superolaterally. B, The finished procedure with stent in place. (From Lawrence PF. *Essentials of Surgical Specialties*. 3rd ed. Philadelphia, PA: Lippincott Williams & Wilkins; 2007.)

Other Anomalies

Exstrophy of the bladder is the result of improper development of the anterior abdominal wall, pelvic girdle, and anterior wall of the bladder. It results in exposure of the posterior wall of the bladder through the abdominal wall and a separation of the symphysis pubis. It is an uncommon anomaly, occurring in 1:30,000 births, and has a 3:1 male predominance. Besides disfigurement and total incontinence, bacterial colonization

and UTIs are common. Often, total urinary tract reconstruction including bladder augmentation and bladder neck reconstruction is necessary to preserve renal function and provide urinary continence. There is an increased risk of adenocarcinoma of the bladder in patients with exstrophy, and they need lifelong follow-up by a urologist.

Urachal persistence can occur as umbilical sinus, abdominal wall cyst, diverticulum at the bladder dome, or fistula from bladder to umbilicus. These are best treated with simple excision. Persistent urachal remnants are also associated with adenocarcinomatous changes. Congenital diverticula are difficult to differentiate from acquired ones. Previously, the presence of muscle in the wall of the diverticulum was considered to indicate a congenital origin, but this is no longer believed to be true. Excision of the symptomatic diverticulum is the treatment of choice in most situations.

Trauma

Bladder injury can occur as a result of penetrating or blunt trauma. Common causes of penetrating bladder injuries are gunshot wounds, stab wounds, and instrumentation. Pelvic fractures can cause puncture of the bladder wall either by sharp fracture edges or bone fragments. Blunt trauma, as occurs in motor vehicle accidents, causes a sudden increase in intravesical pressure, resulting in a bladder wall contusion or rupture. Bladder contusions often result in hematuria, whereas bladder tears may result in intraperitoneal or extraperitoneal extravasation. Traumatic bladder ruptures are often associated with damage to other pelvic and intra-abdominal organs.

Evaluation

Conscious patients with a bladder rupture usually complain of severe suprapubic or pelvic pain with an inability to void. In unconscious patients, however, a high degree of suspicion is essential to make the diagnosis. Bladder ruptures almost invariably cause hematuria, and, if associated with pelvic fractures, a urethral disruption must be suspected. The most dependable diagnostic study for a bladder rupture is a cystogram. However, if accompanying urethral damage is suspected (e.g., because of blood at the meatus), a **retrograde urethrogram** must be performed to exclude a urethral tear before catheterization (Figure 29-19). To perform a cystogram, a scout film is taken: approximately 350 mL sterile contrast is instilled into the bladder (adults), the catheter is clamped, and films are taken (Figure 29-20). Views may include oblique and lateral films in addition to a posterior-anterior image. A postdrainage film must be obtained because approximately 15% of bladder ruptures are diagnosed on the postdrainage film.

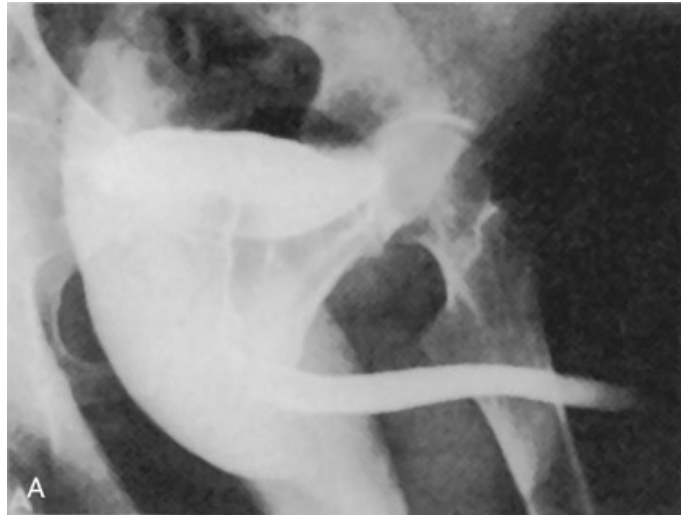

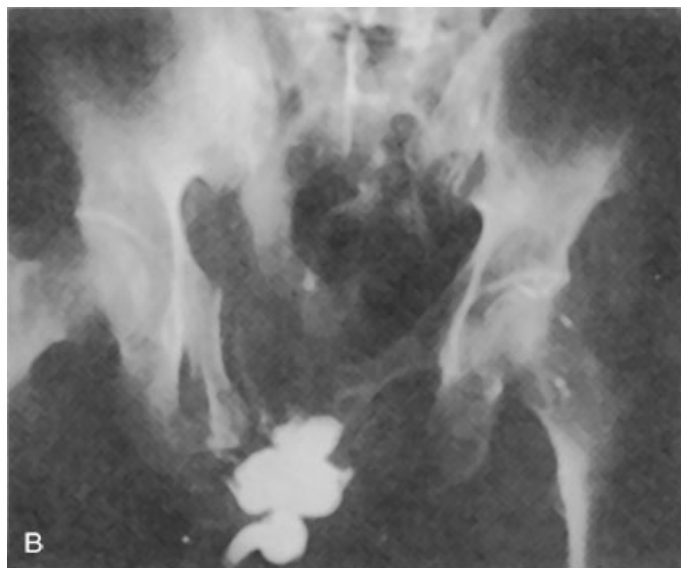

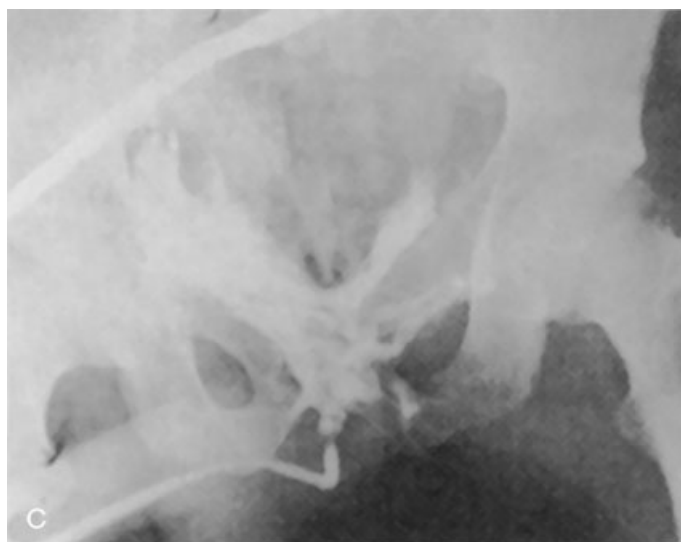

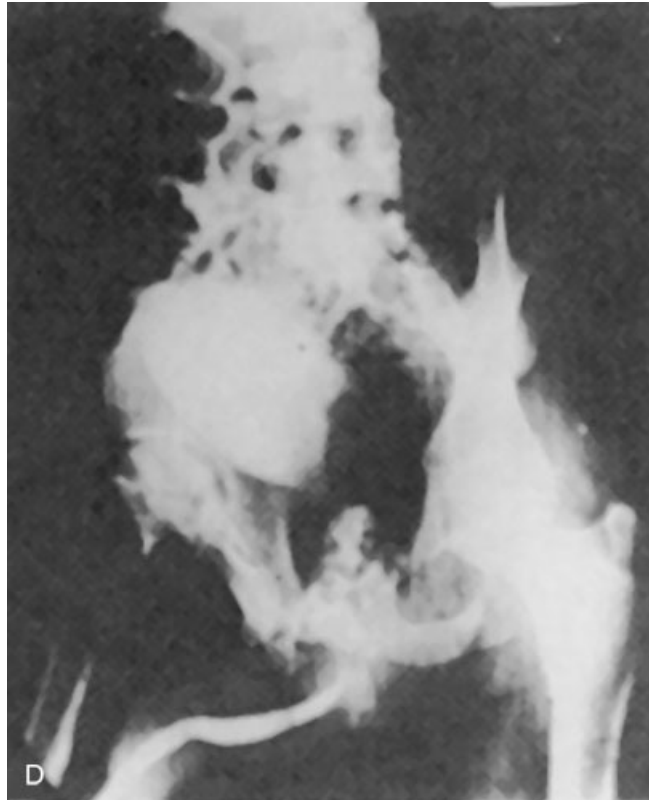

Figure 29-19 A, Normal retrograde urethrogram. The contrast material has been injected during the exposure to ensure delineation of deep bulbar, membranous, and prostatic urethra. **B–D**, Disruption of the posterior urethra in the male. (From Lawrence PF. *Essentials of Surgical Specialties*. 3rd ed. Philadelphia, PA: Lippincott Williams & Wilkins; 2007.)





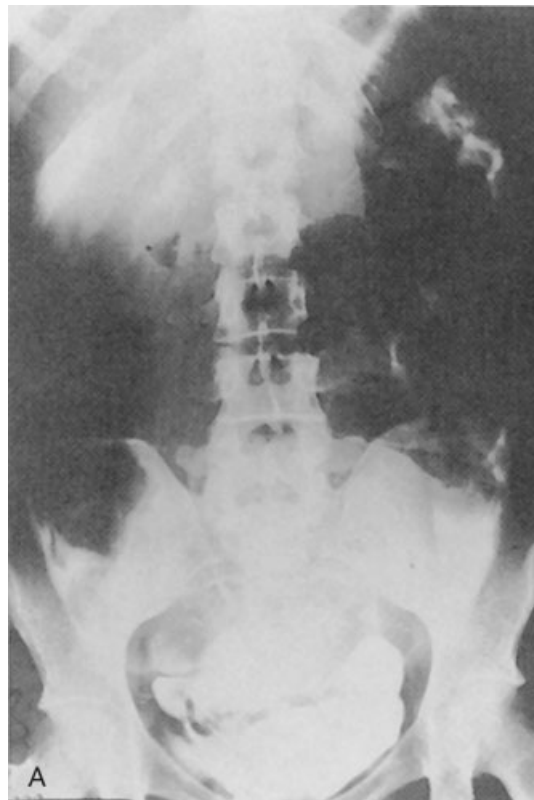

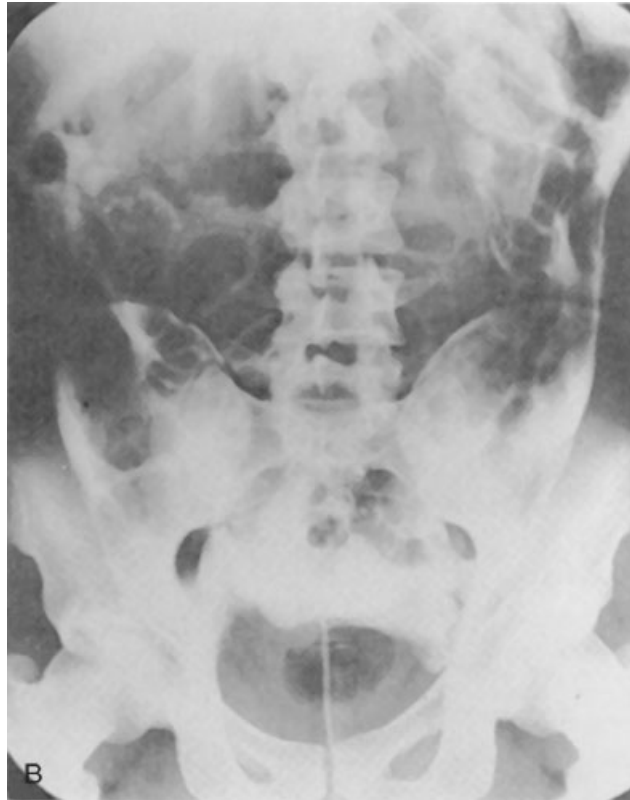

Figure 29-20 Intraperitoneal urinary bladder rupture. A, Pooling of contrast media in the right upper quadrant of the peritoneum. B, The contrast material outlines the peritoneal surface that the bowel interfaces. (From Lawrence PF. *Essentials of Surgical Specialties*. 3rd ed. Philadelphia, PA: Lippincott Williams & Wilkins; 2007.)

Treatment

Small, extraperitoneal ruptures can be managed with 1 to 2 weeks of Foley catheter drainage, with complete healing anticipated. Intraperitoneal bladder ruptures and large or complicated extraperitoneal bladder ruptures require surgical repair.

Repair consists of exploration through a midline intraperitoneal incision, with care taken to avoid the pelvic hematoma, careful inspection of the bladder, closure of the bladder with absorbable suture, and placement of a catheter to provide adequate urinary drainage. Because bladder ruptures are often associated with damage to other intra-abdominal organs, repair is often part of an exploratory laparotomy.

Inflammatory Diseases

Bacterial Cystitis

Patients who have bacterial cystitis have irritative voiding symptoms, including dysuria, frequency, urgency, nocturia, and, if the inflammation is severe enough, gross hematuria. Fever is not common with uncomplicated cystitis, and if present, may indicate an upper tract infection. Bacterial cystitis is much more common in women, with bacteria ascending to the bladder by way of their shorter urethra. Studies indicate that the vaginal introitus becomes colonized with fecal organisms before cystitis. Women who are prone to recurrent UTIs may be predisposed to infections because of increased vaginal and bladder mucosal bacterial

adherence. In men, bacterial cystitis is usually the result of incomplete emptying of the bladder. The most common offending bacteria are the Gram-negative rods of the family Enterobacteriaceae. *E. coli* causes more than 80% of all UTIs.

Evaluation includes a urinalysis to determine the presence of bacteria, leukocytes, and red blood cells. A properly collected urine specimen (i.e., a “clean catch”) for culture and sensitivity is necessary for accurate diagnosis. The initial antibiotic is chosen empirically, usually a drug effective against a broad range of Gram-negative organisms. Antibiotic therapy is then adjusted depending on the culture and sensitivity results. With appropriate therapy, symptoms should resolve in 3 to 5 days.

Further evaluation of the urinary tract, including cystoscopy and radiologic studies, is indicated in children, in men, and in women who do not respond to antibiotic therapy or have multiple recurrent infections. The purpose of evaluation is to detect correctable causes of recurrent infections (Table 29-1). Carcinoma should be considered in patients whose irritative voiding symptoms persist even after sterilization of the urine. To prevent bacteremia, manipulation of the urinary tract should be delayed until after the acute infection has resolved. Evaluation in adults includes CT urogram (a study that combines CT with a postcontrast abdominal film to outline the ureters) or renal ultrasound, urinary cytology, cystoscopy, and possibly a VCUG when reflux is suspected. Children are usually evaluated with a renal ultrasound and a VCUG. Although cystoscopy is of little value in diagnosing bacterial cystitis, it can detect the presence of a neoplasm or stone and may suggest anatomic bladder outlet obstruction.

TABLE 29-1 Correctable Urologic Causes for Recurrent Urinary Tract

Infections
Prostatic hypertrophy
Urethral stricture
Calculus
Chronic bacterial prostatitis
Ureteral reflux
Foreign body
Infected dysplastic or atrophic kidney
Urethral diverticulum
Papillary necrosis
Vesicovaginal or vesicointestinal fistula
Urachal cyst
Ureteral duplication or ectopy
Perivesical abscess

Adapted from Dairiki L, Stamey T. Infections of the urinary tract. In: Walsh PC, Retik AB, Stamey TA, eds. Campbell's Urology. 7th ed. Philadelphia, PA: WB Saunders; 1998.

Interstitial Cystitis

Interstitial cystitis is a syndrome of unknown etiology that is characterized by lower abdominal pain and irritative voiding symptoms. It predominantly affects women and is difficult to manage. Urinalysis occasionally shows microhematuria. Typically, urine cultures for bacteria, fungi, and viruses are negative. Cystoscopically, submucosal petechiae (glomerulations) may be seen. Rarely, a mucosal ulceration (Hunner's ulcer) is seen. Interstitial cystitis is a diagnosis of exclusion. Symptoms wax and wane. In some patients, the pain and urinary frequency become debilitating. Histologically, the bladder is chronically inflamed, and in severe cases, the bladder becomes fibrotic and contracted. Carcinoma *in situ*, which can also cause irritative symptoms in patients with sterile urine, is excluded by urinary cytology and bladder biopsy. Cystoscopy may show a Hunner's ulcer or glomerulations after hydrodistention of the bladder. Biopsies often show evidence of chronic inflammation, mast cell infiltration, and fibrosis. Therapeutic options may include bladder dilatations under general anesthesia and instillation of various substances (including dimethyl sulfoxide, heparin, and amitriptyline). This therapy often brings temporary relief of symptoms. A subtotal cystectomy and augmentation with bowel or a cystectomy with diversion may be necessary in patients with a severely contracted bladder whose symptoms are incapacitating.

Degenerative Diseases

Bladder Fistulae

A fistula between the bowel and the bladder is most commonly caused by sigmoid diverticulitis, neoplasm, Crohn's disease, or penetrating abdominal injury. Patients often present with symptoms of UTI, hematuria, pneumaturia, or fecaluria. Tests that can detect a fistula include water-based contrast enemas, cystogram, cystoscopy, and CT without bladder catheterization (air in the bladder confirms the diagnosis). Treatment usually involves resection of the involved portion of the bowel, with either reanastomosis or colostomy, depending on the etiology. The edges of the bladder fistula are debrided and closed. Vesicovaginal fistula can occur from pressure necrosis during prolonged labor or from surgical injury. Incontinence, the usual presenting symptom, is typically continuous. Diagnosis is made by a cystogram and cystoscopy. IVP or bilateral retrograde pyelography is sometimes necessary to evaluate the upper tracts for obstruction or a ureterovaginal fistula. Small fistulae may be particularly difficult to delineate and may require additional maneuvers, including instillation of methylene blue into the bladder followed by the insertion of a vaginal tampon to detect leakage. Repair of a simple vesicovaginal fistula can often be performed by a vaginal approach.

Urinary Incontinence

Urinary incontinence is the involuntary loss of urine. It is classified as stress, urge, overflow, or total incontinence, according to the symptoms associated with the leakage of urine.

Stress incontinence occurs when a rise in intra-abdominal pressure from coughing, sneezing, laughing, or straining causes urine leakage. The etiology is low resistance between the bladder neck and the urethra. Urge incontinence is an irritative symptom in which leakage is preceded by an urge to urinate, but the patient cannot "make it to the restroom in time." Bladder instability with involuntary contraction is the cause. Overflow incontinence occurs when the bladder overfills, usually from urinary retention, and uncontrollably empties. Urinary retention can be caused by obstruction to outflow or inability of the bladder to contract.

Total incontinence occurs when there is continuous leakage of urine. This type of incontinence is characteristic of a fistula (e.g., a vesicovaginal fistula).

Evaluation

Taking an accurate history is essential in the evaluation of incontinence. The amount of leakage, associated activities, and voiding symptoms must be characterized. A voiding and incontinence diary that records the frequency, timing, and severity of episodes is helpful. In particular, when a patient wears pads, it is helpful to document the number of pads used daily and the degree of saturation that occurs. The medical history should be reviewed for medications, trauma, pelvic or urinary tract surgery, difficult deliveries, malignancy, neuromuscular disorders, diabetes, UTIs, and abnormal bowel habits. In men, a review of erectile and ejaculatory function may show neurologic dysfunction.

The physical examination should include special attention to the abdomen, back, pelvis, and rectum. Perianal sensation, anal sphincter tone, as well as lower-extremity motor and sensory function and reflexes should be evaluated. Women with suspected stress incontinence should be examined in the lithotomy position. Laboratory evaluation should include urinalysis, urine culture, and cytology (when indicated). Other studies that can be performed include a PVR measurement, cystoscopy, and urodynamic evaluation. Upper tract evaluation should be done when indicated but is not a routine part of an incontinence workup.

Treatment

The cause of incontinence dictates the mode of therapy. Detrusor instability without associated obstruction, bladder malignancy, infection, or neurogenic pathology adversely affecting bladder contractility may be treated effectively with anticholinergic medications such as oxybutynin (Ditropan), which causes detrusor relaxation.

Stress urinary incontinence is treated by restoring the bladder neck and urethra to proper anatomic position using one of a number of procedures. The Marshall-Marchetti-Krantz procedure uses an anterior abdominal approach. The bladder and urethra are dissected off the posterior aspect of the pubic symphysis. Heavy, absorbable sutures are placed into the vaginal fascia on either side of the bladder neck and the urethra. These sutures are then placed in the posterior aspect of the symphysis to reposition and anchor the bladder and urethra superiorly and anteriorly (Figure 29-21).

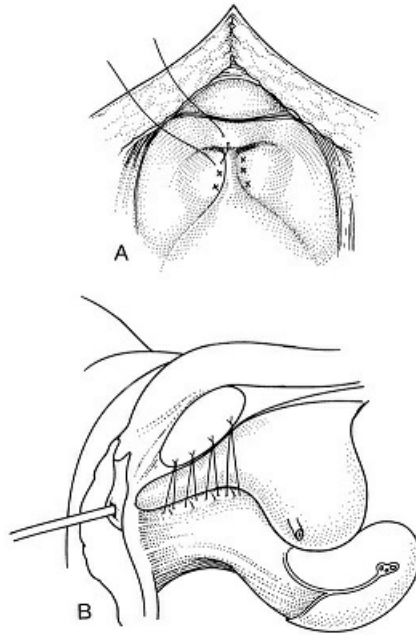

Figure 29-21 Marshall-Marchetti-Krantz procedure. A, Placement of absorbable sutures lateral to urethra and bladder neck as seen intraoperatively. B, Lateral view of completed repair with bladder neck and urethra in proper position. (From Lawrence PF. *Essentials of Surgical Specialties*. 3rd ed. Philadelphia, PA: Lippincott Williams & Wilkins; 2007.)

Elevation of the bladder neck into the proper position can also be accomplished with a suspension procedure using a combined vaginal and suprapubic approach. The Stamey, Raz, and other similar procedures place nonabsorbable sutures through a vaginal incision into the tissue on each side of the bladder neck. In the Stamey procedure, a small piece of Dacron vascular graft placed on the suture near the bladder neck serves as a bolster to prevent the suture from tearing out. In the Raz procedure, the suture is passed several times helically through tissue lateral to the bladder neck, including the urethropelvic ligament. In both of these procedures, suprapubic incisions are used and a needle ligature carrier is passed from the suprapubic incision immediately behind the pubic symphysis through the vaginal incision. Both ends of the bladder neck sutures are passed by this needle into the suprapubic incision. The suspension sutures are then tied over the anterior rectus fascia with enough tension to correct the anatomy but not kink or obstruct the urethra. A suprapubic tube, placed at the time of surgery by some surgeons, serves postoperatively as the primary bladder drainage. Later, as the patient begins to void, it serves to empty any PVRs until normal voiding returns (Figure 29-22).

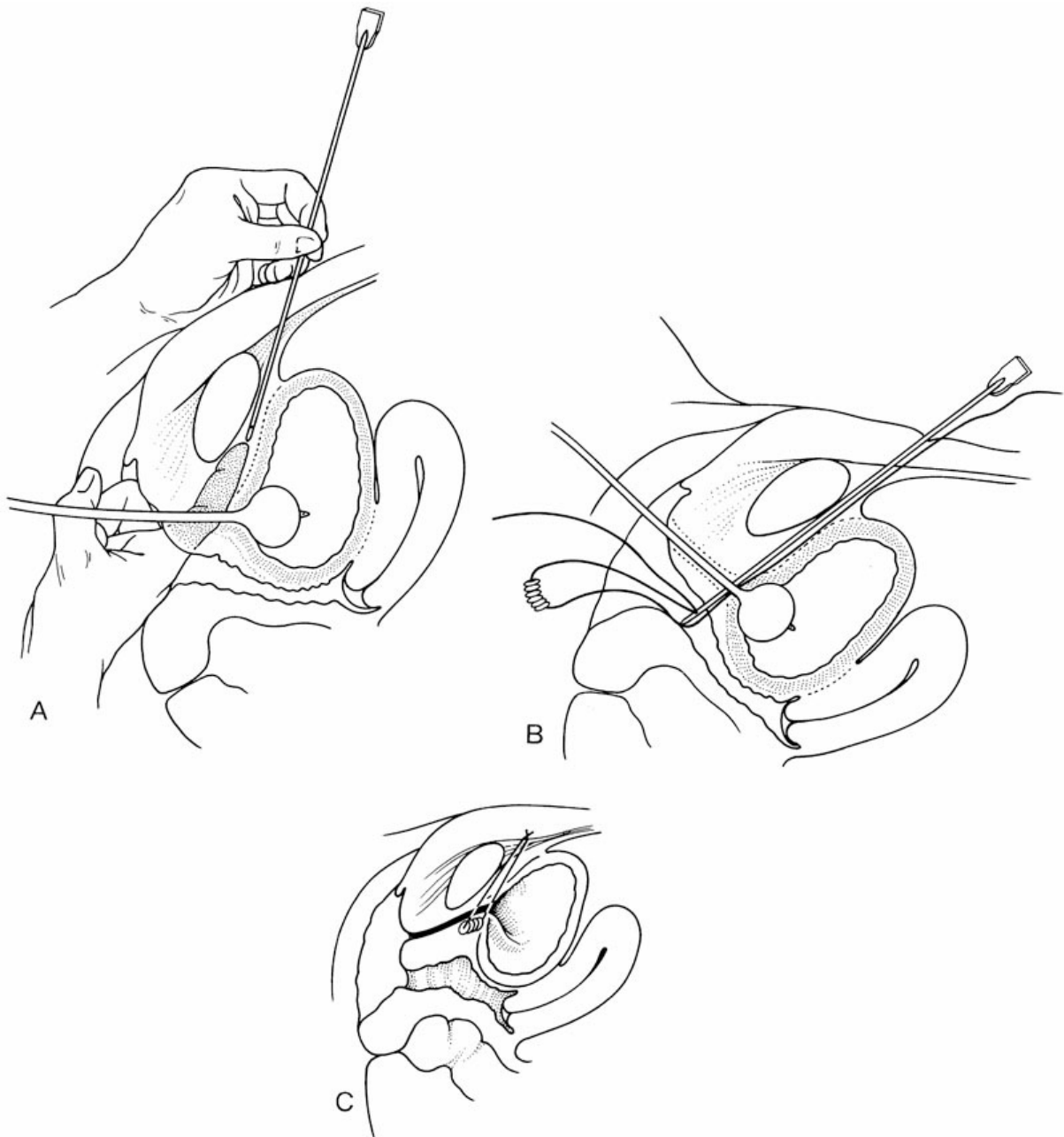

Figure 29-22 Stamey cystourethropexy. A, Lateral view showing passage of ligature carrier from the suprapubic incision, behind the pubic symphysis, and down to the vaginal incision (surgeon's finger is in the vaginal incision). B, Lateral view of ligature carrier with ready-to-pass second end of a suspension suture (note Dacron bolster). C, Lateral view of completed Stamey procedure with corrected position of bladder neck. (From Lawrence PF. *Essentials of Surgical Specialties*. 3rd ed. Philadelphia, PA: Lippincott Williams & Wilkins; 2007.)

Stress urinary incontinence in women, which can be associated with urethral sphincter incompetence and poor coaptation of the urethra leading to poor urethral resistance, is usually treated with a transvaginal “sling” procedure. This procedure can be thought of as a modification of a bladder neck suspension procedure in which fascia or anterior vaginal wall is fashioned as a sling around the urethra. The upward traction of sutures attached to the sling bilaterally reestablishes coaptation and increases urethral resistance. More recently, in the

use of sling procedures for the treatment of female stress urinary incontinence, commercially available “off-the-shelf” materials such as the transvaginal tape are now favored as slings in the treatment of female incontinence. In men, poor urethral resistance can be managed with an artificial urinary sphincter, which is a prosthetic device that includes a cuff that encircles the bulbar urethra, a reservoir that contains fluid, and a pump in the scrotum. The cuff provides adequate urethral resistance. When the patient wishes to void, he uses the pump to transfer fluid from the cuff to the reservoir.

Neurogenic Bladder Dysfunction

Micturition is a complex event requiring coordination between different levels of the central nervous system, the somatic and autonomic systems, and the detrusor and sphincter muscles of the bladder. During the filling phase, the bladder “relaxes” to accommodate an increasing urine volume. This ability to store larger amounts of urine without a significant increase in pressure is called “compliance.” Also, during bladder filling, sphincter muscle tone is increased. Normal micturition, a voluntary event involving complex coordination of the detrusor and sphincter muscles, begins with relaxation of the external sphincter followed by relaxation and opening of the bladder neck and contraction of the detrusor. The normal detrusor contraction lasts long enough to empty the bladder. In the central nervous system, there are highly integrated interrelations between the cerebral motor cortex, basal ganglia, cerebellum, pontine nuclei, and sacral cord nuclei that control voiding. Peripheral detrusor innervation is parasympathetic, mostly from S3 and some from S4. The trigone and bladder neck receive sympathetic output from T11 to L2. The external sphincter (somatic) receives most of its input from S2 via the pudendal nerve. Disruption of any one of these pathways can result in a neurogenic bladder (Table 29-2).

TABLE 29-2 Effects of Neurologic Lesions on Bladder Function

Neurologic Lesion	Urodynamic Findings
Lesions above the brain stem	Involuntary bladder contractions
Complete lesions of the spinal cord above S2 dyssynergia	Involuntary bladder contractions with smooth sphincter synergia and striated sphincter
Brain tumors	Detrusor hyperreflexia, urinary incontinence
Parkinson's disease	Detrusor hyperreflexia, urgency, frequency, urge incontinence
Shy-Drager syndrome	Detrusor hyperreflexia
Lesions above T6	Autonomic dysreflexia
Multiple sclerosis	Detrusor hyperreflexia, urgency, frequency
Diabetes mellitus	Impaired bladder sensation, decreased bladder contractility, impaired urinary flow, residual urine
Tabes dorsalis	Loss of bladder sensation, decreased bladder contractility
Herpes zoster	Urgency, frequency, urinary retention
Disc disease	Detrusor areflexia
Radical pelvic surgery	Urinary retention

Classification

Attempts to categorize the various neurologic bladder disorders have resulted in multiple systems of classification. The system devised by Lapidès is one of the most useful for urologists because it characterizes bladder dysfunction according to urodynamic evaluation.

The uninhibited neurogenic bladder is one that has uncontrolled detrusor contractions with filling. This “**overactive**” **detrusor** is often accompanied by decreased capacity but normal sensation and appropriate sphincter coordination. Patients complain of frequency, urgency, and urge incontinence. Neurologic lesions associated with this type of bladder interfere with the cerebral inhibition of bladder reflexes and include cerebral vascular accidents, tumors, cerebral palsy, dementia, and multiple sclerosis.

The reflex uninhibited bladder occurs as a result of suprasacral spinal cord lesions from trauma, transverse myelitis, cord tumors, or multiple sclerosis with cord involvement. In these patients, phasic uninhibited detrusor contractions occur and may be triggered by intrinsic or extrinsic stimulation. In certain situations, such as a high thoracic or cervical spinal cord injury, the sphincter is often dyssynergic. This is called “detrusor sphincter dyssynergia.” Detrusor contractions can be unsustained, resulting in inefficient emptying. These patients can have no sensation of bladder filling but may have autonomic reflex reactions to bladder distention, such as sweating, headache, severe hypertension, or lower-extremity spasticity. Bladder compliance may be normal or decreased.

The autonomic neurogenic bladder shows no efficient voluntary or involuntary detrusor contractions on CMG. Voiding may be aided by increasing intra-abdominal pressure, but usually, residual urine volume is large. Sensation is reduced or absent and compliance is variable. This type of neurogenic bladder results from damage to the sacral cord, conus medullaris, cauda equina, or sacral plexus from trauma, myelomeningocele, or pelvic surgery.

The sensory neurogenic bladder is one with diminished or absent sensation, no detrusor hyperreflexia, and a large capacity. It results from interruption to sensory pathways from the bladder either in the sacral reflex arc or in the long afferent spinal tracts. It is associated with tabes dorsalis, diabetes, syringomyelia, and pernicious anemia.

A motor paralytic bladder occurs only rarely. Patients with this condition have no detrusor function but have normal sensation and either normal or increased capacity. This type of neurogenic bladder can be caused by poliomyelitis, trauma, meningomyelocele, or other congenital abnormalities.

Evaluation

Urodynamic evaluation of the neurogenic bladder takes several forms. Detrusor function is determined by CMG to evaluate the strength and timing of detrusor contraction and bladder compliance. The CMG also shows uninhibited or hyperreflexic detrusor contractions. Sphincter function is evaluated with urethral pressure studies and EMG. Efficiency of voiding is assessed by PVR measurements. Fluoroscopic voiding studies show the anatomic position of the bladder and urethra, assess bladder neck function and coordination, and detect the presence of VUR. Sensory function is appraised by questioning the patient about the sensation of filling and urgency during a CMG. In addition to urodynamics, renal ultrasound should be performed to

check for hydronephrosis or stone disease, particularly in spinal cord injured patients who are at risk for stones. Serum creatinine should be obtained to evaluate renal function.

Treatment

The therapeutic goals in the management of neurogenic bladder dysfunction are to preserve renal function by preventing renal damage and to normalize urinary tract function as much as possible, especially with respect to continence, bladder emptying, and infection prevention. Anticholinergics (e.g., tolterodine tartrate and oxybutynin chloride) can be useful in suppressing uninhibited detrusor contractions and improving compliance. Clean intermittent catheterization has proven to be an efficient, relatively easy, and safe method of ensuring bladder emptying with a wide range of applications. Because it has a significantly lower rate of infection, it is preferred over chronic urethral or suprapubic catheter drainage. Many patients require a combination of medicines and active drainage. Some patients have bladders that empty poorly and have high intravesical pressures. If these pressures remain elevated over the long term, reflux and infection can lead to renal damage and even renal failure.

It is important to identify patients who have poorly compliant bladders that fill and store at a high pressure, causing ureteral reflux. Intervention is mandatory to prevent the patient from developing irreversible renal damage. Treatment options include anticholinergic medication and intermittent catheterization; if these options fail, augmentation of the bladder with bowel is used. Alternatively, high-pressure filling and storage can be treated in certain cases with a **sphincterotomy**, an endoscopic procedure that cuts the sphincter. This usually promotes incontinence, which is managed with a condom catheter external drainage device; this device connects through tubing to a drainage bag. In the past, sphincterotomy or chronic indwelling catheterization were common treatments for neurogenic bladder dysfunction from spinal cord injury. The current trend is toward bladder augmentation and intermittent catheterization.

Regardless of the regimen used, patient compliance and close follow-up are essential. These patients need an annual evaluation of renal function and upper tract anatomy and possibly cystoscopy. Urodynamic evaluations are repeated as necessary to detect deleterious changes in bladder function that require a change in management.

Malignant Diseases

Bladder carcinoma, the fifth most common malignancy in the American population, is 2.5 times more common in men. It is about five times more prevalent among cigarette smokers and is associated with known carcinogens in rubber and oil refinery workers. Transitional cell carcinoma represents approximately 85% to 90% of tumors. Adenocarcinomas also occur, often in association with a patent urachus and tumors of the bladder dome. Chronic bladder inflammation, which occurs with chronic indwelling Foley catheters or with bladder infections caused by *Schistosomiasis*, is associated with squamous cell carcinoma.

Evaluation

Gross, painless hematuria is a common presenting sign. However, approximately 20% of patients may present with only microscopic hematuria. Irritative voiding symptoms may also suggest a bladder tumor. The evaluation of gross hematuria usually includes imaging of the upper tracts (e.g., IVP or a CT urogram),

cystoscopy, and urine cytology. Bladder cancer is staged primarily according to the depth of tumor invasion, as follows:

Tis = Carcinoma *in situ*

Ta = Noninvasive papillary tumor

T1 = Extension to lamina propria

T2 = Invasion of the detrusor muscle

T3 = Perivesical fat invasion

T4 = Adjacent organ involvement

Treatment

Management of bladder carcinoma depends on tumor stage. For Ta and T1 bladder carcinoma, transurethral resection of the tumor is often the only treatment required. However, if the tumor is recurrent, intravesical chemotherapy or immunotherapy with agents such as thiotepa, bacillus Calmette-Guérin (BCG), and mitomycin-C may be useful. BCG has also been very effective in treating Tis. Use of these agents reduces the recurrence rate by up to 50%. Patients with transitional cell carcinoma of the bladder have an increased incidence of tumors occurring at other sites in the bladder, ureter, or renal pelvis. A close surveillance is mandatory because the recurrence rate in the bladder may be as high as 50% at 5 years. Surveillance protocols include cystoscopy and urinary cytology every 3 to 4 months for the first 1 to 2 years, followed with declining frequency.

BCG is the most commonly used intravesical therapy to prevent recurrence. Usually, a 6-week induction course is given followed by a maintenance regimen for 2 to 3 years. Systemic infection occurs in a small percentage of patients, and fever, dysuria, and hematuria are common during treatment. The risk of progression to muscle invasive disease is relatively low (<10%) for Ta tumors, but increases as tumor stage advances (T1) or with high-grade lesions.

For tumors that invade the bladder muscle, radical cystectomy is recommended. In men, this entails removing the bladder, prostate, perivesical fat, and pelvic lymph nodes; in women, it involves removing the bladder, anterior vaginal wall, uterus, and lymph nodes. Five-year survival rates are approximately 60% after cystectomy for T3 bladder cancer.

Urinary reconstruction may be accomplished with ileal conduit diversion to the skin, which subsequently requires the patient to wear a collection appliance. A continent cutaneous diversion may be created, most often using the right colon, with a tapered and catheterizable efferent limb of ileum. An orthotopic neobladder allows creation of a reservoir using detubularized bowel with direct anastomosis to the urethra. This procedure avoids any cutaneous diversion or need for catheterization.

THE PENIS

Anatomy

The penis is composed of two corpora cavernosa and one corpus spongiosum, which are bound by fibrous tissue called Buck's fascia and covered by skin (Figure 29-23). Each corpus cavernosum has a thick fibrous capsule, the tunica albuginea, which forms around the cavernous sinuses. Distal to the symphysis pubis, the

corpora cavernosa run side by side, divided by a septum. More proximally, the corpora cavernosa separate and fuse to the ischial rami. The corpus spongiosum is positioned ventrally, with its distal portion expanding to form the glans penis. The urethra is enclosed by the corpus spongiosum, traverses the glans penis, and opens as the external urethral meatus. The corpora cavernosa and corpus spongiosum are enveloped by Buck's fascia and covered with skin that is virtually hairless and devoid of fat. The penile skin extends over the glans to form the prepuce or foreskin.

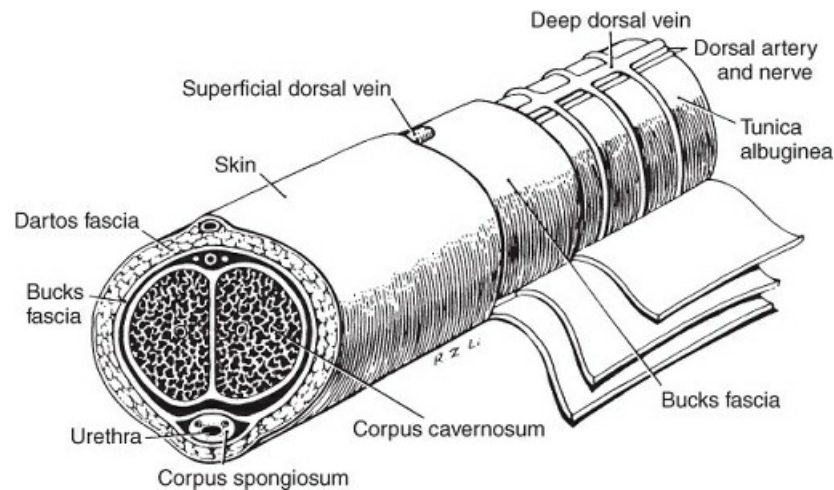

Figure 29-23 Anatomy of the penis. (From Lawrence PF. *Essentials of Surgical Specialties*. 3rd ed. Philadelphia, PA: Lippincott Williams & Wilkins; 2007.)

The major blood supply of the penis is from branches of the internal pudendal artery, which in turn is a branch of the internal iliac artery. Venous drainage from the penis is into the iliac veins by way of the deep and superficial dorsal veins. The lymphatics of the glans penis, corpus spongiosum, and distal corpus cavernosum drain into the external iliac, superficial, and deep inguinal lymph nodes. The proximal corpus cavernosum and posterior urethra drain into the internal iliac lymph nodes.

Trauma

Penile injury may result from blunt or penetrating trauma, avulsion, strangulation, burns, fracture, and, occasionally, biting. When the mechanism of injury indicates that there is a possibility of urethral injury, assessment of urethral integrity with a retrograde urethrogram is mandatory. A careful physical examination is of prime importance. Retrograde urethrography is indicated in all cases of suspected urethral injury, and testicular ultrasound is helpful when testicular injury is suspected.

The management of penetrating penile injuries is variable depending on the presence, extent, and location of urethral or corporal injury. Knife injuries resulting in superficial lacerations may be closed if the wound is clean. Urethral injuries along the anterior urethra can occasionally be immediately repaired or can be managed with suprapubic catheter placement and delayed urethral repair. Repair of complete penile amputations using microsurgical techniques can be attempted if the penis has been properly preserved in cold saline. If repair of the amputated penis is not feasible, then partial penectomy is performed. Injuries that involve the testis require surgical exploration.

Avulsion injury to the skin of the penis may be caused by the patient's clothing and penis becoming entrapped in industrial machinery. Usually, the skin and loose areolar tissue superficial to Buck's fascia are avulsed and deeper tissues are left intact. When sufficient skin remains, the injury can be treated with primary closure. With circumferential penile avulsions, complete interruption of the lymphatic drainage results in chronic lymphedema of skin distal to the injury. Superior cosmetic results are obtained if the skin distal to the injury is removed up to the coronal sulcus and replaced with a split-thickness skin graft.

Penile burns may be caused by thermal, chemical, or electric injury and are managed similarly to burns in other areas of the body. Because penile preservation is the prime objective, extensive debridement should be approached cautiously. One consideration is to avoid prolonged urethral catheterization because this can result in urethral sloughing. When bladder drainage is indicated, especially for longer than 72 hours, a suprapubic tube should be placed.

Fracture of the penis involves rupture of the tunica albuginea of the corpus cavernosum can occur during intercourse. The patient typically reports experiencing a cracking sensation or noise in association with a misguided thrust followed by pain, detumescence, and rapid penile shaft swelling. The immediate management of penile fracture consists of surgical exploration with evacuation of the hematoma and repair of the tunica albuginea.

Malignant Diseases

Premalignant Lesions

Four penile lesions have been identified as premalignant: leukoplakia, Bowen's disease, erythroplasia of Queyrat, and giant condyloma acuminatum (Table 29-3). Leukoplakia appears grossly as a white plaque and is characterized microscopically by acanthosis, hyperkeratosis, and parakeratosis. The treatment is local excision. Bowen's disease typically appears as a solitary, erythematous plaque on the penile shaft. Approximately 25% of patients with Bowen's disease will have a concomitant visceral malignancy. Erythroplasia of Queyrat consists of raised, red, velvety, well-margined areas of the glans penis or coronal sulcus. Both Bowen's disease and erythroplasia of Queyrat histologically appear as carcinoma *in situ* and may be treated by Nd:YAG laser fulguration, local excision, or topical application of 5-fluorouracil. Giant condyloma acuminatum (Buschke-Löwenstein tumor, verrucous carcinoma) is a large, exophytic lesion often grossly indistinguishable from squamous cell carcinoma. Histologically, these lesions are similar to condyloma acuminatum except that the tumor extends into the underlying tissue. Local excision is required, often necessitating partial or total penectomy. Balanitis xerotica obliterans (BXO), also referred to as lichen sclerosus et atrophicus, has been classified as a "premalignant" condition, but is generally benign. BXO presents as white, atrophic, edematous lesions involving the glans penis or prepuce. Histologically, the dermis is composed of abundant amorphous collagen and a lymphocytic infiltrate in the underlying reticular dermis. BXO is often associated with urethral stricture disease that can become progressive to involve the entire anterior urethra. Treatment of BXO consists of topical steroids, and, if there is associated urethral stricture disease, extended meatotomy or open-staged urethral reconstruction is the standard of care.

TABLE 29-3 Premalignant Penile Lesions

Penile Lesion	Gross Characteristics	Microscopic Characteristics	Treatment
Leukoplakia	White plaque	Acanthosis, hyperkeratosis, and parakeratosis	Excision
Balanitis xerotica obliterans	White, atrophic red lesion of glans or prepuce	Abundant, amorphous collagen and lymphocyte infiltrate of reticular dermis	Excision, topical steroids
Bowen's disease	Solitary, red plaque on penile shaft	Carcinoma <i>in situ</i>	Laser fulguration, excision, topical 5-fluorouracil
Erythroplasia of Queyrat	Raised, red velvety lesion of glans or coronal sulcus	Carcinoma <i>in situ</i>	Laser fulguration, excision, topical 5-fluorouracil
Giant condyloma acuminatum	Large, exophytic lesion	Similar to condyloma acuminatum with invasion into underlying tissue	Excision

Squamous Cell Carcinoma

Although rare in the United States, penile cancer is common in men living in hot, humid regions. Poor personal hygiene and retained phimotic foreskin have been implicated in the etiology of penile carcinoma. Penile cancer is extremely rare in men circumcised at birth, with fewer than 10 cases reported. Squamous cell carcinoma of the penis occurs most commonly in the sixth decade. The symptoms are related to ulceration, necrosis, suppuration, and hemorrhage of the penile lesion. The clinical evaluation of patients with penile cancer includes physical examination with palpation of the inguinal region, liver function tests, chest radiograph, CT of the abdomen and pelvis, and bone scan. The most widely used staging system is the TNM staging system. (For detailed information on the staging of penile cancer, see the American Joint Committee on Cancer's *Cancer Staging Manual*, 8th edition. A summary of the stages can be found at <https://www.cancer.net/cancer-types/penile-cancer/stages-and-grades>.)

Small penile cancers limited to the prepuce can be treated by circumcision alone. Partial penectomy with at least a 2-cm margin of normal tissue is used to treat smaller (2 to 5 cm) distal penile tumors (Figure 29-24). The remaining penis should be long enough to permit voiding in the standing position. The 5-year cure rate for patients treated with partial penectomy is 70% to 80%. Larger distal penile lesions or proximal tumors require total penectomy and perineal urethrostomy. If the scrotum, pubis, or abdominal wall is involved, radical en bloc excision may be necessary.

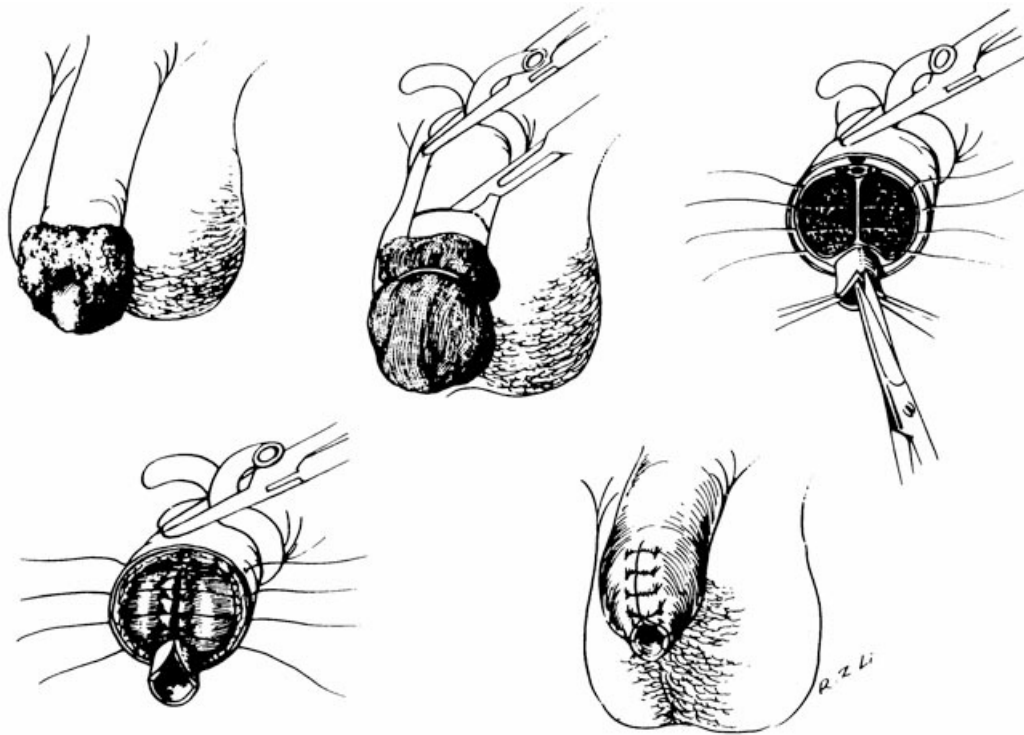

Figure 29-24 Technique of partial penectomy. (From Lawrence PF. *Essentials of Surgical Specialties*. 3rd ed. Philadelphia, PA: Lippincott Williams & Wilkins; 2007.)

Many patients have inguinal lymphadenopathy at presentation. However, inguinal lymph node enlargement before excision of the primary tumor may be the result of infection and not metastatic disease. Thus, clinical assessment of the inguinal region should be delayed 4 to 6 weeks, during which time the patient is treated with antibiotics. If inguinal lymphadenopathy persists or subsequently develops, there is a high likelihood of metastatic lymph nodal disease, and ilioinguinal lymphadenectomy should be performed. However, if inguinal lymphadenopathy resolves, prophylactic lymph node dissection may not be necessary.

Radiation of the primary tumor and regional lymph nodes is an alternative to surgery in patients with small (<2 cm), low-stage tumor. The advantage of radiotherapy over surgery is preservation of the penis. However, control rates are slightly lower than those of surgical excision. Similarly, radiation therapy can cure some patients with inguinal nodal metastases, but at a rate lower than those with ilioinguinal lymphadenectomy.

Acquired Disorders

Priapism

Priapism is the pathologic prolongation of penile erection. Unlike normal tumescence, in priapism, only the corpora cavernosa are turgid, whereas the corpus spongiosum (including the glans penis) remains flaccid. Priapism is characterized as either low flow or high flow. In low-flow priapism, the penile venous outflow is obstructed, which produces sludging and thrombosis of cavernosal blood. Left untreated, the corpora cavernosa become fibrotic because of ischemia and the patient becomes impotent. Etiologies include sickle cell anemia, leukemia, metastatic disease, and intracorporeal injection of vasoactive substances for the treatment of impotency. In high-flow priapism, there is increased blood flow to the penis. It can be caused by injury to the

pelvic vasculature, as in pelvic trauma, with increased blood flow to the penis secondary to a vascular fistula.

The treatment of patients with sickle cell anemia should be directed at the underlying cause. Sickle cell patients should be treated with hydration, alkalization, analgesics, and exchange transfusions.

Patients with priapism caused by intracorporeal injection of vasoactive substances may respond to intracorporeal injection of phenylephrine, especially when the duration of priapism is <6 hours. Otherwise, treatment requires aspiration of the corporal blood with a large needle and corporal irrigation with saline. If this treatment fails, another option is the Winter procedure, as illustrated in Figure 29-25. This procedure involves placing a biopsy needle into the corpora through the glans bilaterally and removing a core of tissue. In this way, a communication between the corpora cavernosa and the corpus spongiosum is created, allowing the blood trapped in the corpora cavernosa to drain through the unobstructed outflow of the corpus spongiosum. In the rare patient for whom the above-mentioned maneuvers fail, open surgery is an option: a formal communication is made between the corpora cavernosa and the corpus spongiosum.

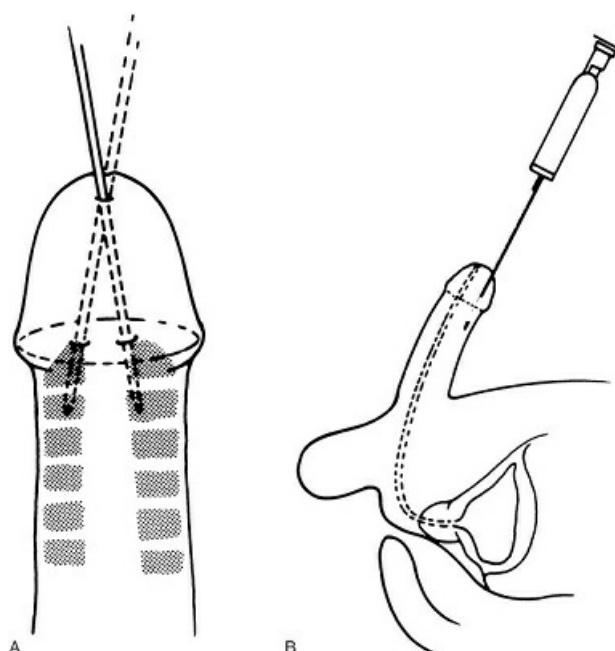

Figure 29-25 Winter shunt for the treatment of priapism. A Travenol biopsy needle is used to create fistulae between the glans penis (corpus spongiosum) and the corpora cavernosa. **A**, Dorsal view. **B**, Sagittal view. (From Lawrence PF. *Essentials of Surgical Specialties*. 3rd ed. Philadelphia, PA: Lippincott Williams & Wilkins; 2007.)

When high-flow priapism is suspected, a corporal blood gas determination should be obtained. In low-flow ischemic priapism, the PO_2 is low. In high-flow priapism, the PO_2 is high and management is pudendal arteriography with selective embolization of the fistula.

Phimosis

Phimosis is the fibrotic contracture of the penile foreskin, prohibiting retraction of the prepuce over the glans penis. The etiology is poor hygiene or infection beneath redundant foreskin, resulting in chronic irritation. Diabetes mellitus is a predisposing factor. Phimosis is often effectively managed with improved hygiene. Elective circumcision is often indicated.

Paraphimosis

When mild preputial contracture is present, the retracted foreskin forms a constricting band proximal to the coronal sulcus that over a prolonged period of time results in edema. The inability to place the foreskin back over the glans is termed “paraphimosis.” Initially, venous occlusion results in edema, which leads to arterial occlusion, and eventually, glandular ischemia. Paraphimosis is a urologic emergency. Manual compression of the glans usually reduces the edema, allowing the foreskin to be reduced (Figure 29-26). If manual compression fails, the constricting preputial band of tissue requires incision. Circumcision should follow the resolution of edema and inflammation.

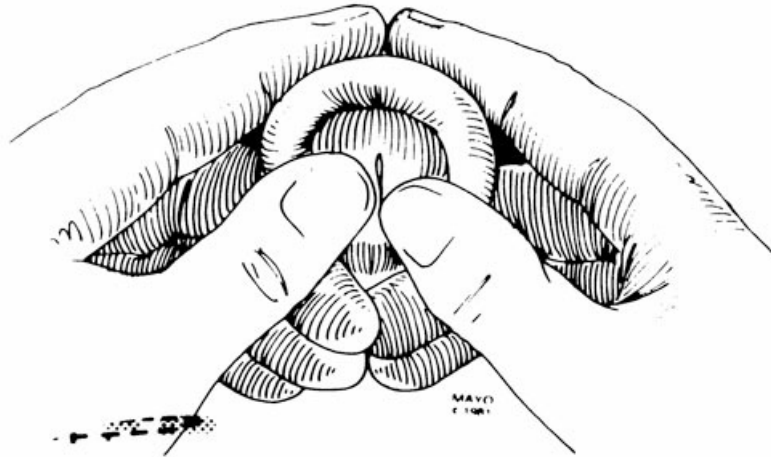

Figure 29-26 Manual reduction of paraphimosis. (From Lawrence PF. *Essentials of Surgical Specialties*. 3rd ed. Philadelphia, PA: Lippincott Williams & Wilkins; 2007.)

Peyronie's Disease

Peyronie's disease is a process involving scarring of the tunica albuginea of the corpora cavernosa, resulting in plaques. Peyronie's plaques are typically located on the dorsal penile surface. The disease is associated with variable degrees of penile curvature that may be sexually incapacitating. The disease is initially termed “immature.” This period, which is variable but often lasts longer than 6 months, is characterized by painful erections, progressive curvature, and induration of the plaque on physical examination. During this immature phase, surgery is absolutely contraindicated. The management is conservative. No one medical treatment of Peyronie's disease is very successful. Conservative approaches include collagenase, vitamin E, and perhaps potassium *p*-aminobenzoate (Potaba) or colchicine. Peyronie's disease can often resolve spontaneously. If conservative management fails and a patient has mature disease (generally defined as unchanged curvature for a 6-month duration with resolution of pain) and curvature that prevents satisfactory intercourse, the erectile function is assessed. If the patient has good erectile function, surgical options to correct the curvature include plication opposite the plaque or incision/excision of the plaque with grafting (e.g., dermis or saphenous vein, or other biomaterials). Erectile dysfunction is often associated with Peyronie's; when this occurs, therapy is directed at treating the erectile dysfunction. As a last resort in a patient with erectile dysfunction, a penile prosthesis is sometimes placed to correct impotency and ensure penile straightening.

Circumcision and Dorsal Slit

Circumcision is the most common operation performed on males in the United States (Figure 29-27). Indications include parental decision, phimosis, cosmetic effect, and malignancy. Contraindications to circumcision include myelodysplasia and hypospadias (because the foreskin may be needed for use during hypospadias repair). In the newborn, a Gomco clamp or Plastibell is usually used without anesthesia. Adults often obtain excellent anesthesia from a local penile block; circumcision may be performed as an outpatient procedure.

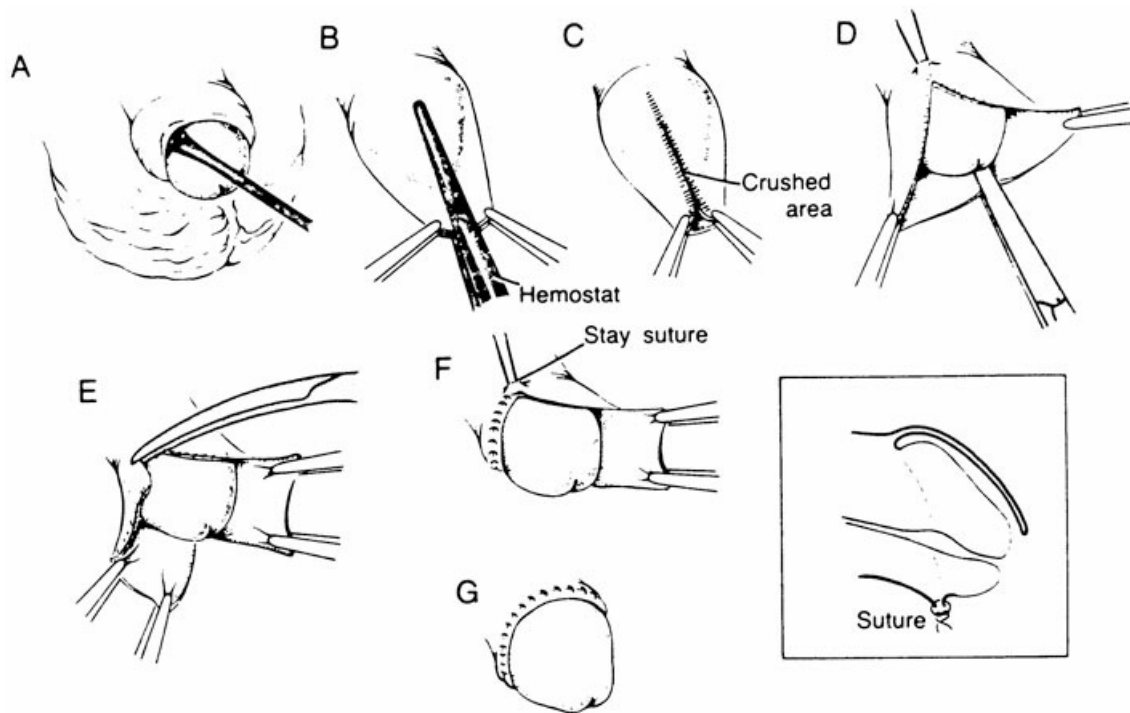

Figure 29-27 A to G, Freehand circumcision. (From Lawrence PF. *Essentials of Surgical Specialties*. 3rd ed. Philadelphia, PA: Lippincott Williams & Wilkins; 2007.)

After appropriate preparation and draping, a straight hemostat is placed on the middle of the dorsal surface of the prepuce. The hemostat is removed, and a dorsal slit is performed by cutting the crushed foreskin proximally to within 1 cm of the coronal sulcus. The prepuce should now easily retract to expose the glans penis. If only a dorsal slit is to be performed, the cut edges are hemostatically approximated by absorbable interrupted sutures. If a circumcision is to be done, the cut edges of the dorsal slit are not sutured. A similar incision is made in the ventral surface of the prepuce to the frenulum. Occasionally, bleeding from a frenula artery will require ligation. With the foreskin divided in two, redundant prepuce is excised. Hemostasis is secured with electrocautery or absorbable sutures. It should be stressed that cautery should not be used in conjunction with Gomco or similar metal clamps because severe cautery injuries to the glans penis could result. The mucosal and cutaneous surfaces of the foreskin are then approximated using interrupted absorbable sutures.

THE URETHRA

Anatomy

The male urethra is divided into posterior and anterior portions (Figure 29-28). The posterior portion includes the prostatic urethra and the membranous urethra (which is the location of the external striated sphincter). The anterior portion consists of the urethral meatus, the fossa navicularis, the penile urethra, and the bulbar urethra. The prostatic urethra is lined by transitional epithelium; the membranous, bulbous, and penile sections of the urethra are lined by pseudostratified or stratified columnar epithelium; the external urethral meatus is lined by squamous epithelium. Paired bulbourethral (Cowper's) glands, located in the membranous urethra, produce a clear viscous fluid (sometimes called the "pre-ejaculatory fluid") and secrete into the bulbous urethra. Multiple glands of Littre, which also produce a pre-ejaculatory fluid, line the penile urethra. The lymphatic drainage of the posterior urethra is directly into the obturator and iliac nodes, whereas that of the anterior urethra is through the deep inguinal nodes into the iliac nodes.

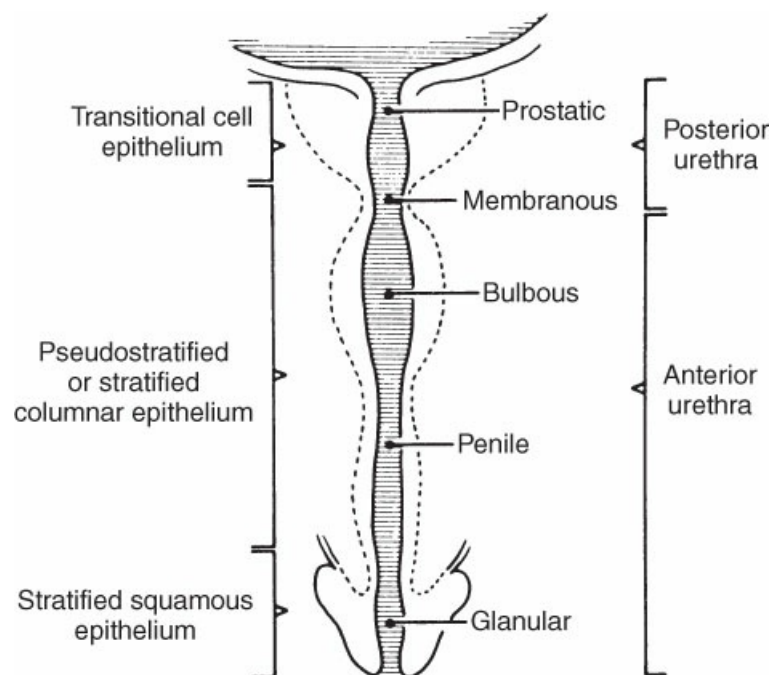

Figure 29-28 Anatomy and cell types lining the male urethra. (From Lawrence PF. *Essentials of Surgical Specialties*. 3rd ed. Philadelphia, PA: Lippincott Williams & Wilkins; 2007.)

The female urethra, about 4 cm long (Figure 29-29), lies immediately anterior to the vagina; its external urethral meatus opens 2 cm posterior to the clitoris. Transitional epithelium lines the proximal third of the female urethra and stratified squamous epithelium lines the distal two-thirds. The periurethral glands of Skene are homologs of the male urethral glands and empty into the distal urethra. The proximal female urethra drains into the iliac lymph nodes and the distal portion into the inguinal lymph nodes.

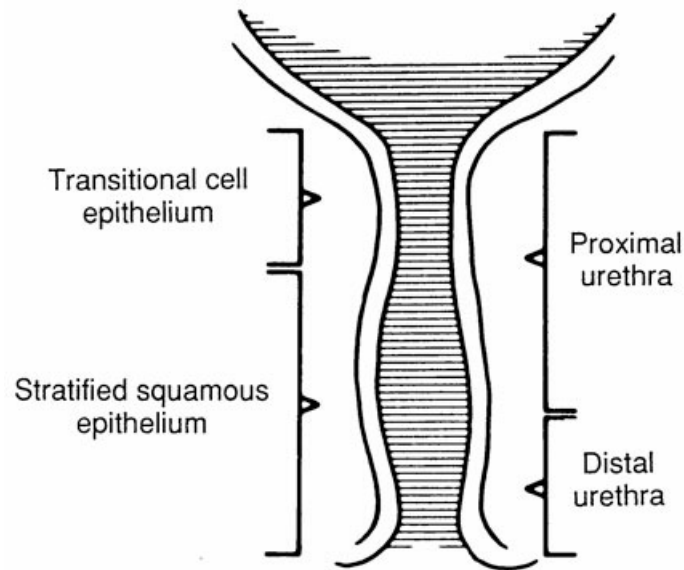

Figure 29-29 Anatomy and cell types lining the female urethra. (From Lawrence PF. *Essentials of Surgical Specialties*. 3rd ed. Philadelphia, PA: Lippincott Williams & Wilkins; 2007.)

Trauma

Anterior urethral injuries usually result from blunt trauma, such as straddle injuries, in which the bulbous urethra is injured. Prostatomembranous urethral injuries occur in approximately 10% of patients who sustain pelvic fractures in motor vehicle accidents or occupational injuries. Urethral injury should be suspected in patients with blood at the urethral meatus, inability to void, or penile or perineal edema and ecchymosis. If Buck's fascia remains intact, extravasation of blood and urine are confined to the penile shaft (Figure 29-30).

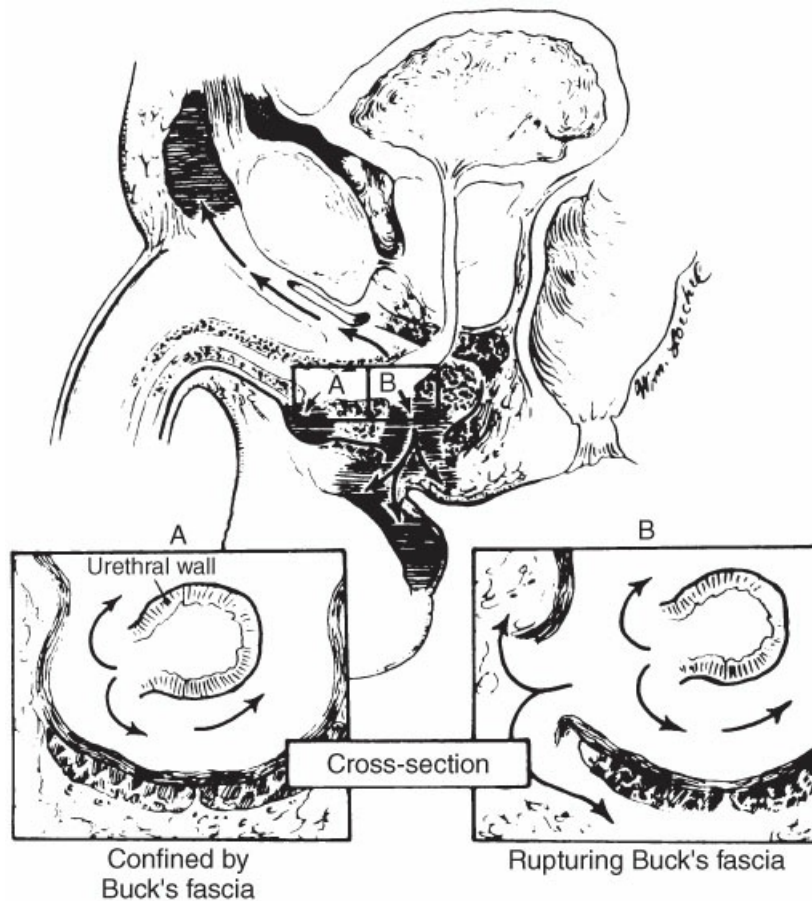

Figure 29-30 A and B, Straddle injury to the bulbous urethra demonstrating pathways of blood and urine extravasation. (From Lawrence PF. *Essentials of Surgical Specialties*. 3rd ed. Philadelphia, PA: Lippincott Williams & Wilkins; 2007.)

Evaluation

On retrograde urethrography, a partial urethral rupture is suggested when there is both urethral extravasation and passage of contrast into the bladder. Extravasation without passage of contrast into the bladder suggests a complete urethral rupture (Figure 29-31).



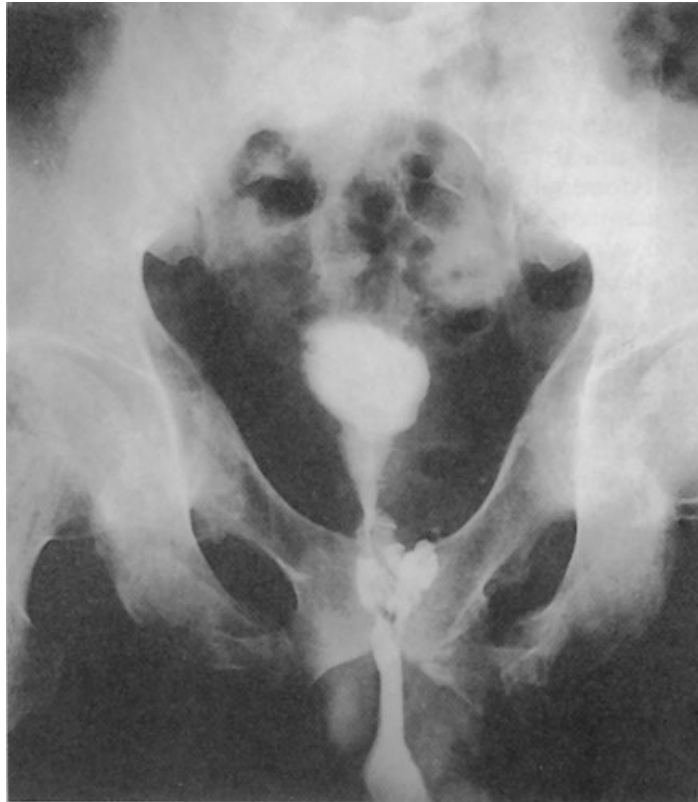

Figure 29-31 Retrograde urethrogram showing retroperitoneal extravasation of contrast caused by a traumatic posterior urethral rupture. (From Lawrence PF. *Essentials of Surgical Specialties*. 3rd ed. Philadelphia, PA: Lippincott Williams & Wilkins; 2007.)

Treatment

Small, incomplete anterior urethral ruptures with extravasation limited by Buck's fascia are initially treated by draining with a urethral catheter or by performing a suprapubic cystostomy. Patients who sustain a posterior urethral injury associated with a pelvic fracture require a suprapubic tube. In addition, an aligning urethral catheter can be placed, if possible, but this procedure is controversial. In general, posterior urethral disruptions are managed by a minimum of 3 months of suprapubic diversion and delayed urethral reconstruction via a perineal approach with excision of the stricture and a primary anastomosis. Infrapubectomy may be needed to achieve exposure of a patent urethra proximal to the obliteration.

Malignant Diseases

Male Urethral Carcinoma

Urethral carcinoma is rare and usually occurs after 60 years of age. Approximately 80% are squamous cell cancers. In the absence of metastatic disease, partial or total penectomy is the treatment of choice when the distal urethra is involved. Proximal urethral cancers are managed with urethrectomy and cystoprostatectomy.

Female Urethral Carcinoma

Urethral cancer is the only genitourinary malignancy that occurs in women more often than in men. The usual presenting symptom is a papillary or fungating urethral mass or urethral or vaginal bleeding. Local tumor extension into the vagina and bladder neck is common. Lymphatic spread of distal urethral lesions is by way

of the inguinal nodes, whereas that of proximal urethral tumors is by way of the iliac nodes. When present, inguinal lymphadenopathy usually indicates metastatic disease. Noninvasive distal urethral lesions are often squamous cell cancers and can be managed with distal urethrectomy. Proximal and panurethral cancers are managed by chemotherapy or radiation therapy followed by radical excision. The aforementioned represents general guidelines for the management of localized disease. The treatment of an individual patient may vary depending on a number of factors, including general health status, nodal status, and the extent of involvement of the primary tumor.

Urethral Strictures

Urethral strictures were once considered to be most often caused by gonococcal urethritis. The most common causes of anterior urethral strictures today are straddle injury (e.g., a bicycle accident long ago) and instrumentation of the urethra. Obstructive voiding symptoms (e.g., those encountered with prostatism) are common complaints. Occasionally, UTI or inability to pass a urethral catheter may lead to the initial diagnosis.

Evaluation

When a urethral stricture is suspected, cystoscopy will diagnose a stricture. However, the urethra is usually seen only up to the point of narrowing, and the scope cannot be passed proximally. A retrograde urethrogram along with a VCUG will outline the exact location, caliber, and length of a urethral stricture.

Treatment

In the past, most strictures, regardless of the length, were initially managed with one or more dilations or endoscopic incisions (direct visual internal urethrotomy) of the strictures. These treatments were often performed without preoperative imaging studies. The modern management of urethral stricture disease requires complete diagnostic evaluation with retrograde and antegrade imaging and urethroscopy before a discussion of treatment options. The treatment that is best for a patient depends on the length and location of the stricture. If the stricture is truly discrete (<1 cm) and mucosal in character, dilation or urethrotomy may be curative. Longer strictures and recurrent strictures can also be managed with the above-mentioned modalities. However, the recurrence rate is high, approaching 100% when multiple prior endoscopic treatments have failed. The advantages of dilation and urethrotomy are that they are less invasive than open surgery. These procedures are an excellent option when the patient wants to “manage” the stricture.

When the goal is to permanently cure the disease, open urethral reconstruction offers the highest success when properly performed using dedicated equipment and instruments. For example, a short bulbar urethral stricture (Figure 29-32) can be treated with open excision and primary anastomotic repair, with a permanent cure rate of >98%. When strictures are long or more distally located, open repair requires tissue transfer. Tissues that can be used to enlarge the narrowed urethra include preputial skin as a flap or graft, or a graft of buccal mucosa.



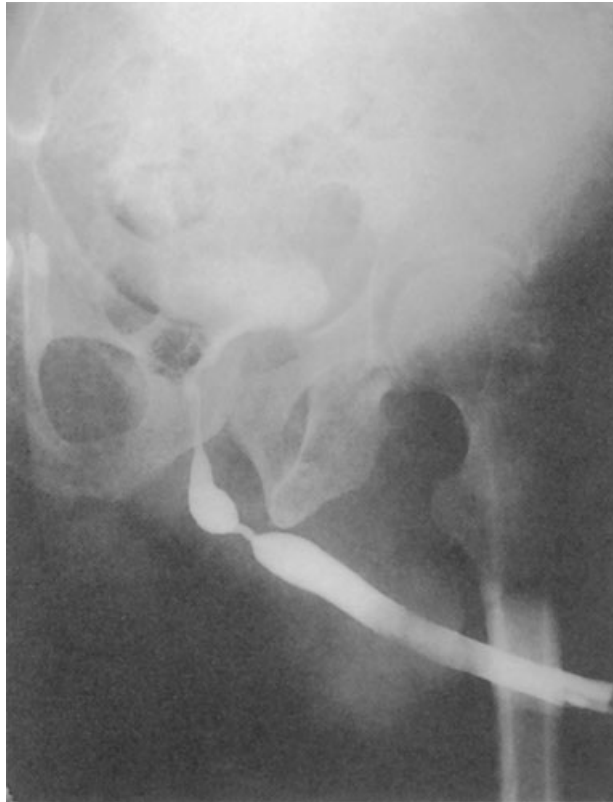

Figure 29-32 Retrograde urethrogram showing bulbar urethral stricture. (From Lawrence PF. *Essentials of Surgical Specialties*. 3rd ed. Philadelphia, PA: Lippincott Williams & Wilkins; 2007.)

Congenital Disorders

Posterior Urethral Valves

The most common type of **posterior urethral valve** anomaly (type I) consists of paired folds of mucous membranes that extend from the distal portion of the prostatic verumontanum and meet anteriorly in the membranous urethra (Figure 29-33). Posterior urethral valves cause a variable degree of urethral obstruction, with resultant bladder distention, VUR, hydroureteronephrosis, and renal damage. Today, it is commonly diagnosed on antenatal ultrasound, with bladder distention, echogenic hydronephrotic kidneys, and oligohydramnios. In severe cases, placement of a vesicoamniotic shunt may reverse the oligohydramnios, allowing the lungs to develop and the pregnancy to be carried to term. The diagnosis is suggested in newborns with poor urinary streams or inability to void, and suprapubic or flank masses. VCUG may show the valves, but a more consistent finding is a dilated posterior urethra, with secondary findings of bladder and upper urinary tract obstruction.

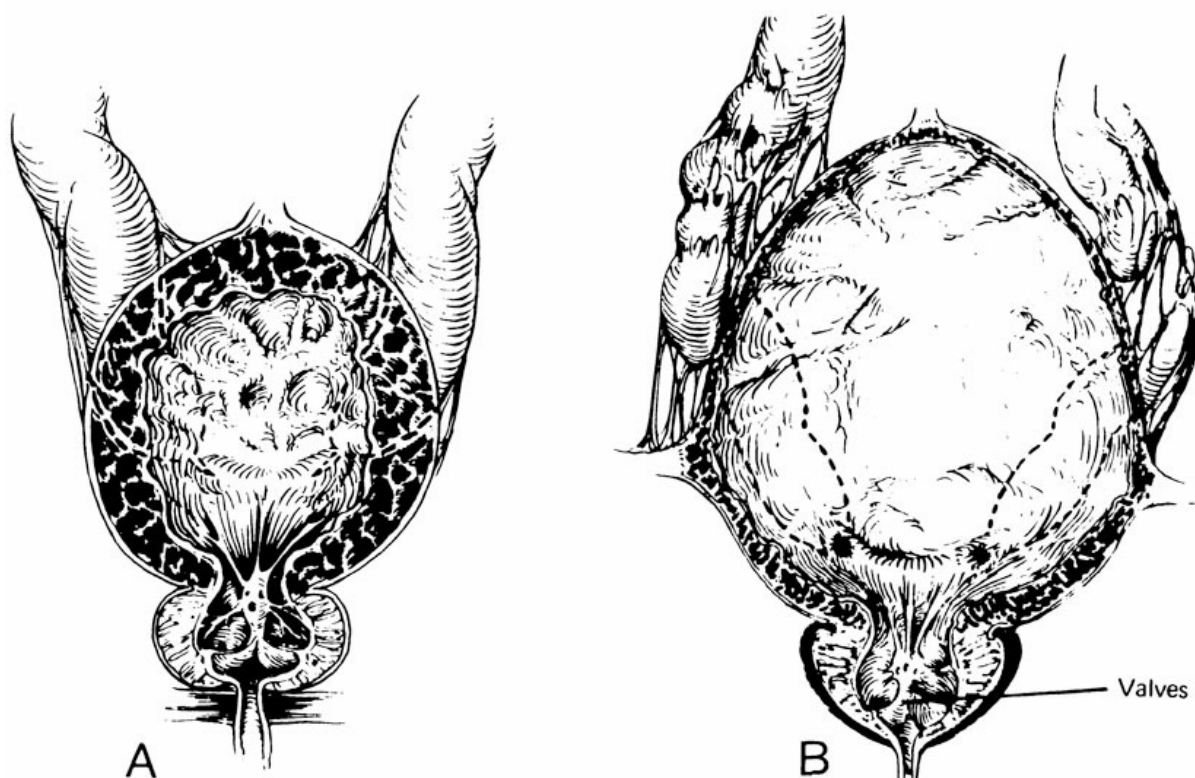

Figure 29-33 Posterior urethral valves. A, Dilation of the prostatic urethra, hypertrophy of vesical wall, and trigone in stage of compensation; bilateral hydroureters caused by trigonal hypertrophy. B, Attenuation of bladder musculature in stage of decompensation; advanced ureteral dilation and tortuosity, usually secondary to vesicoureteral reflux. (From Lawrence PF. *Essentials of Surgical Specialties*. 3rd ed. Philadelphia, PA: Lippincott Williams & Wilkins; 2007.)

Initial treatment consists of placing either an 8-French infant feeding tube as a urethral catheter or a percutaneous suprapubic tube. Fluid, electrolyte, and acid–base status must be optimized. After the patient is stable, endoscopic valve ablation may be performed; alternatively, the bladder dome may be opened onto the lower abdomen (cutaneous vesicostomy) and endoscopic valve ablation performed another time.

Hypospadias

Hypospadias is one of the most common congenital anomalies, occurring in 1:300 live male births. In hypospadias, the urethral meatus is located on the ventral penile surface proximal to its normal position at the tip of the glans penis (Figure 29-34). Classification is based on the location of the meatus, which may be perineal, penoscrotal, shaft, coronal, or glanular. Usually, the prepuce is incompletely developed and is present as a dorsal hood. Additionally, remnants of the corpus spongiosum distal to the urethral meatus form fibrous bands termed “chordee,” producing ventral penile curvature. When the chordee is released during hypospadias repair, the meatus often retracts more proximally, resulting in a greater distance between the hypospadiac and normal meatal positions. In boys with perineal hypospadias, the scrotum is bifid (resembling labia majora), the testes are often undescended, and the penis is small (resembling a hypertrophied clitoris); gender assignment may be difficult.

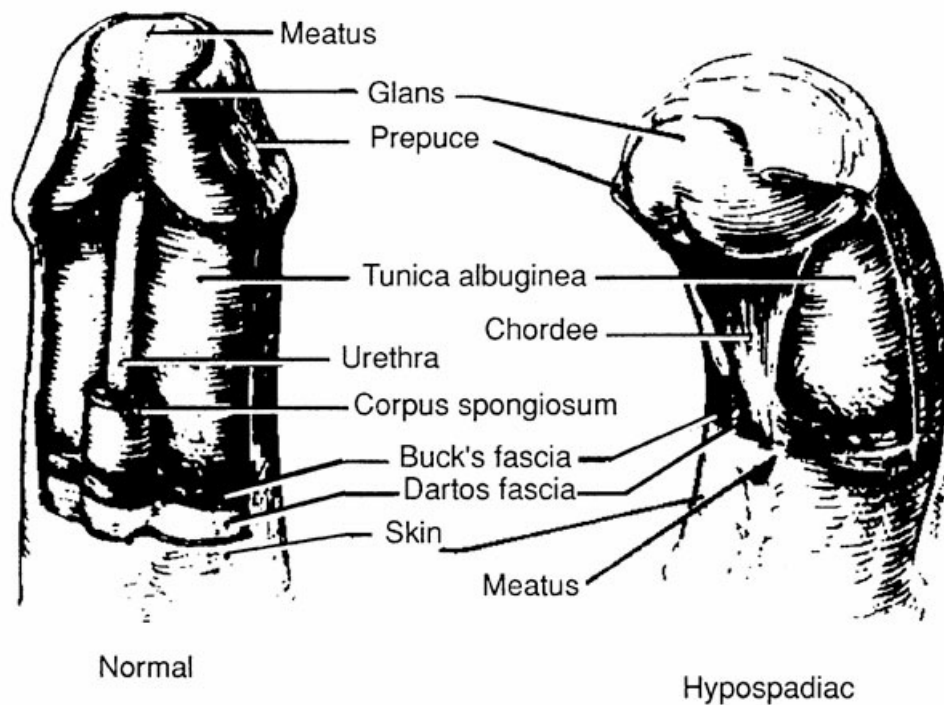

Figure 29-34 Comparison of normal and hypospadiac penis showing chordee. (From Lawrence PF. *Essentials of Surgical Specialties*. 3rd ed. Philadelphia, PA: Lippincott Williams & Wilkins; 2007.)

The goals of hypospadias repair are twofold. First is the correction of penile curvature, which is usually accomplished by releasing the chordee, either by simply degloving the phallus or by placing dorsal plication sutures in the dorsal corpora cavernosa. Second is the creation of a new urethra to bridge the gap between the hypospadiac meatus and the tip of the penis. Numerous techniques of hypospadias repair exist, including dorsal urethral incision with ventral urethral tubularization (Snodgrass repair), penile skin flap repairs, and in complex and revision cases, reconstruction with the use of buccal or split-thickness skin grafts. To minimize the psychological effects of genital surgery, it is best that hypospadias repair be performed before the child is 1 year old.

Infectious Diseases

Gonococcal Urethritis

Gonorrhea is caused by the pathogen *Neisseria gonorrhoeae*, an anaerobic Gram-negative diplococcus, which is transmitted during sexual intercourse. After an incubation period of 2 to 14 days, most men present with a yellowish urethral discharge caused by anterior urethritis. Other symptoms may include dysuria, urethral itching, and urinary frequency. About 25% of infected males remain asymptomatic and serve as a reservoir. Diagnosis is made by obtaining a urethral specimen (swab) for culture using Thayer-Martin medium. If rectal or oral intercourse is suggested by the history, rectal and pharyngeal cultures are recommended. If a presumptive diagnosis of gonococcal urethritis is made, patients and their sexual contacts are treated without waiting for the culture reports. Ceftriaxone 250 mg given once intramuscularly is considered the treatment of choice.

Nongonococcal Urethritis

Nongonococcal urethritis is characterized by dysuria, urinary frequency, periurethral itching, and a clear or white mucoid discharge. *C. trachomatis* is the most common causative agent. The incubation period is 1 to 3 weeks. The diagnosis of nongonococcal urethritis is made by cultures of the urethral swab, not the exudate. *C. trachomatis* and *Ureaplasma urealyticum* are sensitive to doxycycline; 100 mg is given orally twice daily for 7 days. It has recently been shown that a single dose of azithromycin (1 g orally) is equivalent in efficacy to a 7-day course of doxycycline and is currently the treatment of choice. In clinical practice, patients suspected of having a sexually transmitted disease from gonorrhea or chlamydia are usually managed for both agents with swabs for both pathogens and then treated with both ceftriaxone and azithromycin.

THE TESTES, MALE INFERTILITY, AND IMPOTENCY

The Testes

Embryology and Anatomy

The testes develop embryologically from a long band of mesoderm on the posterior abdominal wall (retroperitoneum), the genital ridge. Because of differential growth, by the seventh month of gestation, the testicle lies just inside the internal inguinal ring. The gubernaculum (rudder) is a thick, inelastic structure connecting the lower pole of the testicle to the genital eminence, which leads the testicle through the inguinal canal into the scrotum during the eighth month of gestation. During its descent, the testicle becomes invested with a number of coverings (Figure 29-35). The peritoneum surrounds the anterior four-fifths of the testicle and becomes the tunica vaginalis. The superior portion remains as the tubular processus vaginalis, which shortly collapses and obliterates. The internal oblique fascia becomes the cremasteric (suspender) fibers, which act as a thermoregulator, elevating the testicle during periods of cold.

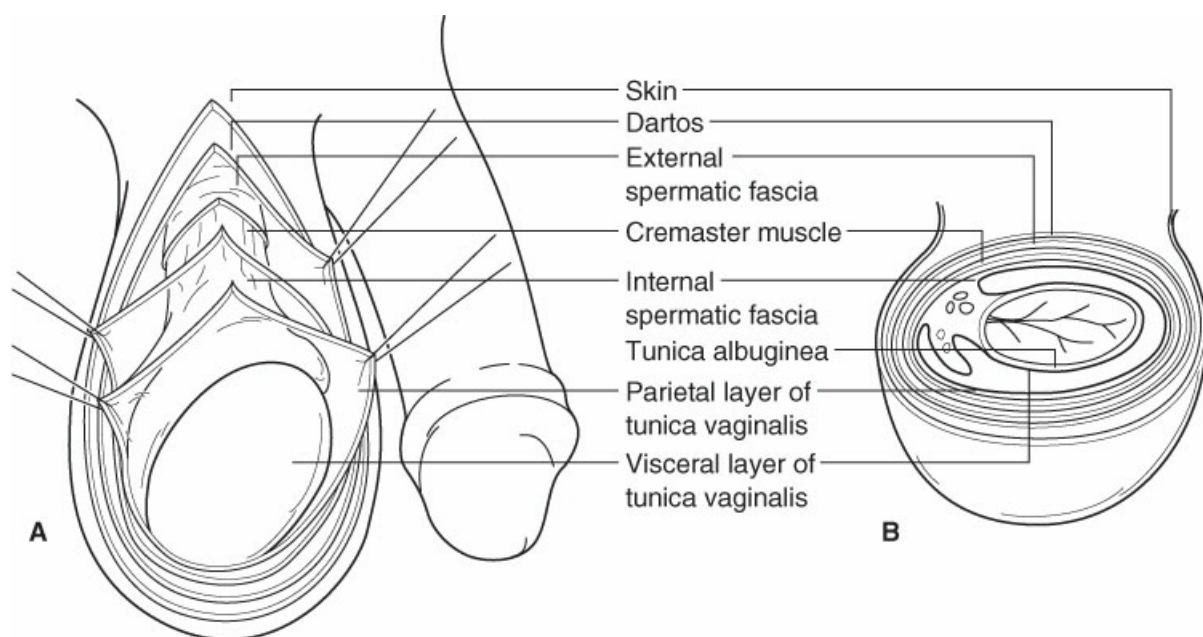

Figure 29-35 A and B, Coverings of the testicle. (From Lawrence PF. *Essentials of Surgical Specialties*. 3rd ed. Philadelphia, PA: Lippincott Williams & Wilkins; 2007.)

The main arterial supply to the testicle, the internal spermatic artery, arises from the aorta below the renal artery. Additional arterial inflow arises from the deferential artery, a branch of the inferior vesical artery, and from the external spermatic (cremasteric) artery, a branch of the inferior epigastric artery. The venous drainage parallels the arterial supply. A deferential vein drains into the hypogastric vein, an external spermatic vein drains into the epigastric vein, and an internal spermatic vein drains into the vena cava on the right and the renal vein on the left. Because of the juxtaposition of the mesonephric and genital ridges, the lymphatic drainage of the testicles is to the preaortic and precaval region. This knowledge is essential in considering the spread of testicular malignancy.

Congenital Disorders

Testicular Abnormalities

One of the more common abnormalities seen in newborn boys is cryptorchidism, which is a nonpalpable testicle. The incidence of this abnormality decreases with age, from 3.4% seen in term infants to 0.7% seen in infants at 9 months of age. The incidence is high with prematurity. If an empty scrotum is found, anorchia, nondescent, or retractile testis is possible. (See Chapter 11.)

Anorchia occurs in 3% to 5% of all cases explored for nonpalpable testes. Most are caused by prenatal torsion or vascular accidents, rarely by agenesis. At exploration, a vas deferens is found adjacent to the spermatic vessel, with a bud of scar representing the infarcted testicle (blind ending vas). Unilateral anorchia is of minimal concern; the contralateral testicle is usually larger, and spermatogenesis and hormonal function do not appear to be affected. Bilateral anorchia leads to sterility and the need for hormone replacement at puberty.

Retractile testes are caused by overactivity of the cremasteric musculature. They are easily pulled into the scrotum, but retract promptly into the groin. Most descend properly at puberty. This phenomenon underlines the need to examine the infant in a warm environment with gentle manipulation of the inguinal region.

Undescended testicles usually lie along the usual course of descent, from the retroperitoneum to the external inguinal ring. Rarely, the testicular descent is aberrant and the testicle may be found in the perineum in front of the anus. Most commonly, if the undescended testicle is not palpable within the inguinal canal, it is found just inside the internal inguinal ring. If neither testicle is palpable, but present, a stimulatory test with human chorionic gonadotropin (hCG) will cause an increase in serum testosterone. If no surge is noted, the diagnosis of intersexuality should be entertained. If a surge is noted with bilateral, and sometimes unilateral, cryptorchidism, treatment with exogenous hCG may occasionally lead to descent. In general, studies such as CT and ultrasound are not useful for locating nonpalpable testicles. Laparoscopy is often useful to locate intra-abdominal testes or to confirm the diagnosis of an absent testis. An intra-abdominal testicle must be brought down because the undescended testicle has 48 times greater incidence of testis malignancy. The contralateral descended testicle also has an increased risk of malignant degeneration. Unfortunately, surgical orchidopexy (movement of the testicle into its normal position) does *not* reduce these risks, but does allow earlier diagnosis of future malignancies. Men with a history of testicular maldescent also have an increased risk of subfertility. A number of epididymal abnormalities are also seen with testicular nondescent, including an elongated epididymis, detachment from the testicle, and partial disruption.

Patent Processus Vaginalis

The processus vaginalis, the tube of peritoneum extending from the abdominal cavity to the tunica vaginalis, usually closes and involutes before birth. When it does not, the child presents with an inguinal hernia. A patent processus vaginalis is found in 4.4% of full-term and up to 13% of premature infants. If the processus is completely open, herniation of abdominal viscera may occur with possible strangulation, dictating emergency surgical correction. If the processus partially closes, a hydrocele forms, which increases in size if the infant is upright or cries. If a hydrocele is not apparent, gentle examination may show a fuller cord on one side. During examination, rubbing the cord between the thumb and forefinger may give the sensation of silk rubbing on silk (i.e., the “silk glove” sign) when the peritoneal sac is palpated. Spontaneous obliteration of the processus vaginalis may occur after birth. If the hydrocele persists after 1 year of age, varies in size (communicating hydrocele), or is symptomatic, repair is necessary. Repair consists of simple high ligation of the patent processus vaginalis at the internal inguinal ring.

Testicular Cord Torsion

Neonates who present with an acutely hard, enlarged scrotal mass that does not transilluminate may have incarcerated inguinal hernia, torsion of a testicular appendage, trauma-induced scrotal hematoma, or testicular torsion. In the newborn, torsion is extravaginal; that is, the epididymis, testicle, and tunica vaginalis all twist within the internal spermatic fascia with resultant organ infarction. Examination of the scrotum in the early phase of torsion will sometimes demonstrate a testicle lying in the transverse plane rather than in the normal longitudinal position. Occasionally, the epididymis may be palpable in the abnormal anterior position rather than in the normal posterior medial position. Loss of cremasteric reflex can be seen in 95% of patients with testicular torsion. An incarcerated hernia is sometimes diagnosed with ultrasound or stethoscope. Auscultation of bowel sounds in the scrotum indicates trapped bowel contents.

Intravaginal torsion occurs more commonly in the adolescent period. In this entity, the tunica vaginalis surrounds the testicle instead of being fixed posterolaterally. The testicle is then free to twist inside the tunica, similar to the clapper within a bell. The patient presents with an acutely swollen, tender testicle that may preclude examination. The testicle may be retracted high in the scrotum, or the epididymis may be in an abnormal position. A thorough history may elicit previous episodes of transient testicular pain. Torsion may follow vigorous activity, but it is rarely caused by it. Differential diagnosis includes trauma, epididymo-orchitis, torsion of a testicular appendage, scrotal insect bites, viral orchitis (chickenpox, mumps, coxsackievirus, infectious mononucleosis), or testicular cord torsion. Torsion of a testicular appendage may have a blue dot sign, in which the infarcted appendage is seen through the scrotal skin as a blue infarcted area. Epididymo-orchitis is extremely rare in the adolescent age group and in the absence of pyuria should not be considered.

If the diagnosis is in doubt, color Doppler ultrasonography should be performed to evaluate testicular blood flow and intrascrotal anatomy. If testicular cord torsion is a possible diagnosis, the patient should undergo surgical exploration. Temporizing maneuvers of icing the scrotum, blocking the cord with an anesthetic, or attempting manual detorsion may be used while awaiting operating room availability. Because prolonged torsion (>6 hours) may lead to irreversible testicular damage with resultant subfertility, correction should proceed quickly. If a bell clapper deformity is noted at surgery, it should be assumed to be present

bilaterally, and simultaneous contralateral testicular fixation can prevent subsequent contralateral torsion.

Trauma

Although the testicles hang freely within the scrotum and are relatively resistant to trauma, a direct blow to the organ may lead to injury. It is important to determine if the tunica albuginea of the testicle is intact because this influences the management. If a patient has a scrotal hematoma and an intact testicle, conservative management is the standard of care. If a tunica albuginea is torn, the patient is managed with scrotal exploration, with the removal of defunctionalized seminiferous elements and closure of the tear. An ultrasound examination is often helpful in assessing the integrity of the tunica albuginea.

Scrotal Infections

Infections involving the scrotal skin include cellulitis caused by Gram-positive bacteria, treated with antibiotics such as cefazolin or cephalexin, and candidal fungal infection, treated with a topical antifungal medication.

A rare but dreaded infection involving the scrotum is necrotizing fasciitis (Fournier's gangrene), a process associated with a mixed infection involving the subcutaneous tissue. Associated conditions may include diabetes, obesity, urethral stricture, and perirectal disease. The scrotum becomes erythematous, tense, and moist. The gangrene spreads rapidly and can progress along the anterior abdominal wall with associated crepitus. Wide debridement and drainage of the affected area, as well as the administration of broad-spectrum antibiotics, is essential. Without immediate aggressive surgical management, the Fournier's gangrene can lead to the patient's death.

Malignant Diseases

Testicular cancer is the most common solid malignancy in men between the ages of 18 and 35. Finding a scrotal mass is a frightening experience for a young man, and fear of malignancy may lead to denial.

Evaluation

The patient presenting with a scrotal mass should be questioned as to how long the mass has been present and whether it is increasing in size or painful or has been preceded by infection, trauma, or surgery. After the scrotum is examined manually, a bright light is placed behind the mass in an attempt to transilluminate it. Transillumination implies fluid with probable hydrocele or spermatocele as the etiology. If the testes are seen to float in the middle of the cystic mass, the mass is a **hydrocele**, caused by decreased absorption of fluids by the parietal layer of the tunica vaginalis, leading to a fluid collection between the two leaves of the tunica. If, however, the mass sits above or below the testes, it is probably a **spermatocele**. Both entities are benign, but the distinction is important if surgical correction is entertained. If the mass is adjacent to the spermatic cord and is tubular with a bag of worms sensation, it is probably a **varicocele**: a dilated segment of internal spermatic vein. Varicoceles are seen in approximately 15% to 20% of all men and need correction only if there is ipsilateral pain, testicular atrophy, or subfertility. The etiology of this abnormality is unknown, but because of its predilection for left-sided occurrence, a valve abnormality is a common explanation. If the mass does not transilluminate but appears to be localized to the head or tail of the epididymis, it most likely is a sperm granuloma, an epididymal cyst, a benign epididymal adenomatoid tumor, or rarely, a mesothelioma of the

epididymis, which has malignant potential.

A mass that involves the testicle has a high probability of malignancy. Real-time ultrasonography of the mass can be performed to help differentiate the various causes of scrotal masses, but surgical exploration is usually necessary for both diagnosis and treatment. Because of the lymphatic drainage of the testicle, a scrotal incision is contraindicated. If a malignancy is present, lymphatic drainage patterns are altered and future treatment compromised. Therefore, a groin incision should be made in the region of the midinguinal canal. The spermatic cord is atraumatically occluded and the testicle brought into the surgical field and exposed. If a tumor is present, the cord structures are ligated with a silk suture and the testicle is removed.

Treatment

Testicular malignancies can be divided into germ cell (which arise from the germinal elements) and non-germ cell tumors (which arise from the mesodermal elements of the testicle). Germ cell tumors, the most common, are discussed in the following section.

Germ cell tumors of the testicle are divided into seminomas and nonseminomas. Seminomas do not undergo further neoplastic transformation, whereas nonseminomas differentiate along extraembryonic lines (e.g., in choriocarcinoma or yolk-sac tumors) or intraembryonic lines (e.g., in a teratoma). Before radical orchiectomy, certain tumor markers are obtained. α -Fetoprotein (AFP) has a half-life of 5 to 7 days and, when elevated, is diagnostic of nonseminomatous tumor components. β -hCG has a shorter half-life and may be elevated in either seminoma or nonseminomatous tumor. Because AFP is produced by endodermal cells lining the yolk sac, it will not be elevated in a pure seminoma. β -hCG, however, is produced by the syncytiotrophoblastic cell and may be found in 30% to 40% of seminomas.

Tumor markers are important in the management of testicular cancer. For example, if the AFP (made by a nonseminomatous tumor only) is elevated after orchiectomy and the testicle has pure seminoma, either the pathologist missed nonseminomatous cells in the specimen or there are nonseminomatous cells elsewhere. If the AFP or β -hCG is elevated before orchiectomy, extragonadal cancer is indicated.

After radical orchiectomy (removal through an inguinal incision), tumor staging is performed with retroperitoneal CT (supplanting lymphangiography), chest radiographs (with or without CT scan), and postoperative tumor markers. Clinical and pathologic staging is complicated, but usually follows the outline in Table 29-4.

TABLE 29-4 Staging of Germ Cell Tumors

Stage I	Metastatic workup negative; preoperative markers, if positive, normalize; tumor isolated to the testicle
Stage IIA	Microscopic retroperitoneal disease
Stage IIB	Minimal retroperitoneal disease on radiographic studies (<5 cm)
Stage IIC	Bulky retroperitoneal disease (>5 cm)
Stage III	Disease beyond retroperitoneal lymph drainage, or positive markers after retroperitoneal lymph node dissection

Seminomas usually cause diffuse enlargement of the testis. The cut tissue is glistening white. Microscopically, there is a monotonous overgrowth of large round cells with clear cytoplasm. Lymphocytic

infiltration is found in 20% of cases. After the histologic diagnosis is made, staging is completed (according to Table 29-4).

Seminoma is an exquisitely radiosensitive tumor. Stages I and IIa seminoma are usually treated with moderate doses of retroperitoneal radiation therapy. For bulky retroperitoneal or distant metastatic disease, platinum-based chemotherapy is the first-line treatment.

For stage I nonseminomatous disease, retroperitoneal lymph node dissection is a good option. In this procedure, lymph node packets adjacent to the aorta and vena cava medial to the ureters are removed. (Additional details regarding this technique, including templates of the dissection, can be found in the urologic atlas and textbooks listed at the end of this chapter.) Preservation of sympathetic nerve fibers within the dissection preserves ejaculatory function in most men. Careful surveillance without node dissection is an option for some men, but is usually not recommended.

For more advanced or metastatic tumors, platinum-based chemotherapy is used. A 5-year survival rate exceeding 70% is achieved, even in the presence of metastatic disease. Resection of any abdominal mass is required after chemotherapy to identify any residual cancer or to remove mature teratoma, which may gradually enlarge.

Male Infertility

Of all newly married couples, 15% experience difficulty conceiving a child. Statistics show that 60% of fertile couples will conceive within 3 months of unprotected intercourse, and 90% within 1 year. Therefore, each partner merits evaluation if no pregnancy occurs within 1 year of unprotected intercourse. This section will limit itself to male infertility. A male factor is causative in 40% of cases, and partially responsible in an additional 20%.

Evaluation

A complete history should include obtaining information about the following:

- Childhood illnesses (e.g., mumps) and previous groin, scrotal, or bladder surgical procedures
- Problems with delayed or premature puberty
- Previous viral illnesses (because spermatogenesis takes approximately 90 days)
- Medications that may cause fertility abnormalities (e.g., cimetidine, Macrochantin, Azulfidine)
- Toxin exposure and marijuana or cigarette smoking
- Knowledge of fertility timing (the couple may be having intercourse too often, not often enough, or timing it incorrectly)
- Use of lubricants (some are spermicidal)

Physical Examination

The physical examination includes the following: examining the genitalia; the body habitus for Klinefelter's syndrome; the visual fields and olfactory sense to ascertain possible pituitary or hypothalamic lesions; the chest for gynecomastia; the penis for lesions; the urethral meatus for position and size; the vas deferens and epididymis (palpated for abnormalities); the testicles (palpated and sized with an orchidometer, noting consistency and abnormalities). The presence of a varicocele should be documented.

Semen Analysis

The mainstay of male evaluation is semen analysis. Because the findings of this analysis may vary, three fresh ejaculates, obtained after 24 hours of sexual abstinence, are examined within 1 hour of collection. The complete ejaculate is collected in a wide-mouthed glass jar (plastic may be spermicidal). Semen analysis results should be discussed in terms of adequacy as determined by the World Health Organization (Table 29-5), rather than in terms of average or normal. Parameters measured include sperm density, motility and morphology, and ejaculate volume. Problems with fertility can occur when there is a low volume. Causes of a low volume include a decreased serum testosterone, retrograde ejaculation into the bladder, and ejaculatory duct obstruction.

TABLE 29-5 Standards for Adequate Semen Analysis

Ejaculate volume	1.5–5.0 mL
Sperm density	>20 million/mL
Motility	>60%
Grade of motility	>2 (scale 1–4)
Morphology	>60% normal

As determined by the World Health Organization.

Treatment

Patients with retrograde ejaculation can be diagnosed by an evaluation of a postejaculatory urine specimen for the presence of sperm. The treatment of retrograde ejaculation is sympathomimetic medication, such as pseudoephedrine. If this fails, sperm can be harvested from the bladder, washed, and used for intrauterine insemination. Tests for ejaculatory duct obstruction include fructose ejaculatory analysis, because fructose is normally produced by the seminal vesicles. Its absence in the ejaculate indicates a lack of seminal vesicle fluid in the ejaculate. TRUS is now used more often to evaluate patients for ejaculatory duct obstruction, which can often be successfully treated with transurethral resection of an ejaculatory duct stenosis.

Patients with azoospermia without the above-mentioned etiologies may have vasal agenesis, a condition that warrants an evaluation to rule out cystic fibrosis. These patients may be candidates for microsurgical epididymal sperm aspiration. Patients with azoospermia, atrophic testicles, and a high follicle-stimulating hormone level usually have intrinsic testicular failure. Testicular biopsy may show sperm that can be extracted. Unfortunately, these patients are usually infertile and adoption may be the best option. Normal testicular biopsy findings and azoospermia with a normal ejaculate volume suggest obstruction at the level of the vas deferens or epididymis. These patients may be candidates for scrotal exploration, vasography, and vasovasostomy or vasoepididymostomy.

If a varicocele is present in a patient with a low sperm count or abnormal functional parameters (oligoasthenospermia), varicocele repair is an option.

Impotency

In the past, most men with erectile dysfunction were thought to have an underlying psychological

abnormality. However, recent advances in knowledge of the mechanisms of erections have led to findings of organic impairment in over 85% of these men.

Erections involve neurologic, endocrine, and vascular events. The ability to obtain and maintain an erection requires adequate arterial inflow, smooth muscle relaxation in the erectile corporal tissues, and storage of blood within the corpora cavernosa at high pressures. Sexual stimulation and arousal, associated with libido that is in part mediated by testosterone, lead to neurologic events with nitric oxide release from nonadrenergic, noncholinergic neurons. This leads to increased cyclic guanosine monophosphate (cGMP) production, leading to corporal smooth muscle relaxation. Dilation of arteries and arterioles and blood flow to the penis increases, and venous outflow decreases, trapping the blood in the corporal tissue. A disturbance of one or more of the above-mentioned processes causes erectile dysfunction. Erectile impotence is classified according to four main categories: vasculogenic, endocrinologic, psychogenic, and neurogenic. However, several of these components are often present in a given patient.

Vasculogenic

Vasculogenic disorders probably are the most common cause of erectile dysfunction. Arterial insufficiency is worsened by hypertension, hyperlipidemia, diabetes mellitus, and cigarette smoking. Pelvic trauma can lead to a focal arterial injury. An inability to store venous blood in the corporal tissue may occur secondary to a venous leak, where inflow is adequate, but the blood does not become trapped.

Endocrinologic

Endocrinologic syndromes associated with a low-serum testosterone, decreased libido, and erectile dysfunction include hypogonadotropic hypogonadism and pituitary adenoma. The first hormonal test in the evaluation of impotence is a serum testosterone level, keeping in mind the circadian nature of testosterone release. If the testosterone level is low, gonadotrophins and prolactin levels are drawn. Hyperprolactinemia (associated with a low testosterone) may be caused by a pituitary lesion; when this condition is found, an MRI of the brain is indicated. Although rare, a pituitary adenoma can present as erectile dysfunction.

Psychogenic

Psychogenic factors may be a component contributing to erectile dysfunction or may be entirely responsible. Testing to determine if impotence is psychogenic is performed selectively. One test, nocturnal penile tumescence, uses rapid eye movement sleep erections, which occur in otherwise healthy men. The absence of erectile function during normal sleep suggests organic impairment, whereas normal erectile function at night indicates psychogenic impairment.

Neurogenic

The most common neuropathic lesions are caused by spinal cord injury, multiple sclerosis, alcoholism, and diabetes. Surgery (e.g., radical prostatectomy) may lead to injury to the neurovascular bundles as they course posterolaterally between the prostate and the rectum.

Evaluation

A number of tests can be performed to evaluate erectile dysfunction. Nocturnal tumescence testing, duplex ultrasound of the penis before and after a pharmacologically induced erection,

cavernosometry/cavernosography, and pudendal arteriography are used for evaluation. These tests are not routinely performed in most patients, because the results may not affect treatment decisions. Exceptions include young patients with pelvic trauma who may benefit from revascularization if a discrete arterial injury is the etiology of impotence.

Treatment

PDE-5 inhibitors such as sildenafil, vardenafil, and tadalafil are the first-line therapy for most erectile dysfunction. These agents work by inhibiting phosphodiesterase, a compound that breaks down cGMP, which is necessary for smooth muscle relaxation in the penis. The result is that cGMP is increased, promoting smooth muscle relaxation and erectile function. This medication is highly effective in most patients, and alternate treatments should be considered only if PDE-5 inhibitors fail.

Other treatment options include observation and a vacuum erection device (pump placed over the penis that can cause an erection as a vacuum is created), with or without use of a constriction band at the base of the penis to maintain the erection induced by the vacuum pump. Another option is the administration of a urethral suppository of alprostadil or the intracavernous injection of vasoactive medications. These treatments involve the administrations of medications that cause smooth muscle relaxation in the penis. An option that should be considered as a last resort is a penile prosthesis.

SKILLS

Bladder Catheterization (Male)

1. Have all materials to be used opened and ready to use before beginning any aspect of the procedure. Once the procedure is initiated, one hand is always holding the penis or spreading the labia; therefore, it is essential that everything be ready for use and available within reach of the other hand. Items needed are the catheter (usually 16 French) and a drainage bag, lubrication (to coat the tip of the catheter or inject into the urethra), a cleansing agent (e.g., povidone-iodine [Betadine]) and an applicator, a 10-mL syringe filled with water, drapes, and sterile gloves.
2. Drape the field with the patient in the supine position. With one hand, grasp the penis with upward traction, retracting the foreskin completely if the patient is uncircumcised. With the other hand, clean the meatus and glans with antiseptic solution. The hand that is not holding the penis is used to perform the remainder of the procedure.
3. Coat the catheter tip with a water-soluble lubricant. Excellent lubrication of the urethra facilitates catheter passage. Injecting 10 mL of lubricant into the urethra, as well, is recommended. Prefilled tapered-tip syringes that contain a lubricant and lidocaine are commercially available (Uro-jet). Alternatively, a 10-mL syringe can be filled with lubricant during the setup.
4. Slowly pass the catheter to the end until only the portion of the catheter in the area of the balloon port remains visible (2 to 3 inches) (Figure 29-36). Do not stop when urine is first visible. The catheter must be inserted all way to the bifurcation of the Foley balloon port.
5. Look for urine return, then inflate the balloon with 7 to 10 mL water.
6. Connect the catheter to the drainage bag, and tape the catheter to the thigh.

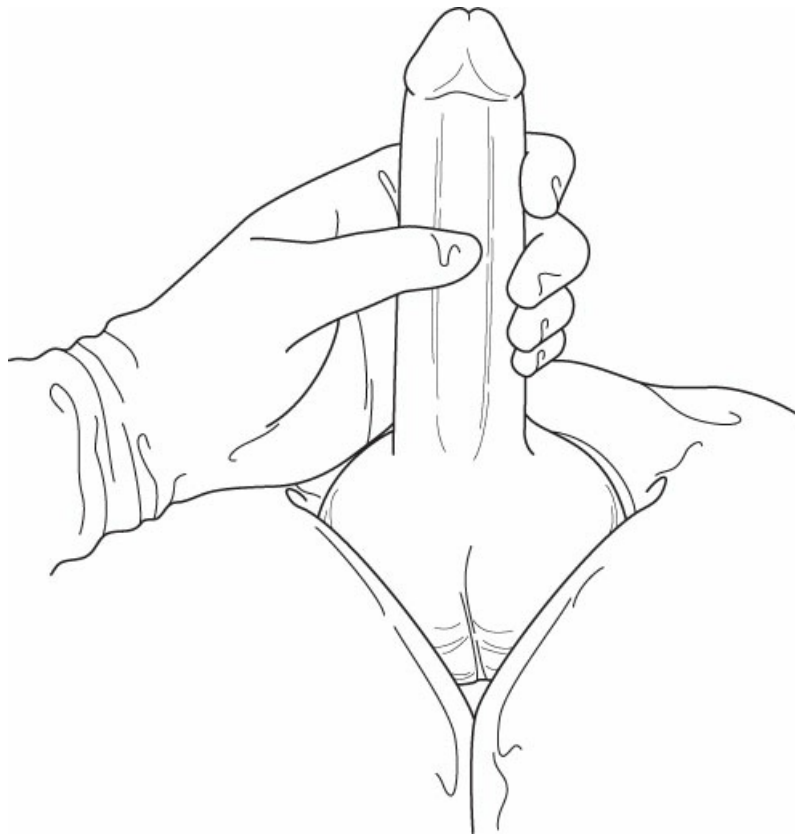

Figure 29-36 Catheterization of a male patient. (From Lawrence PF. *Essentials of Surgical Specialties*. 3rd ed. Philadelphia, PA: Lippincott Williams & Wilkins; 2007.)

Bladder Catheterization (Female)

1. Place the patient in the frog-leg position. When practical, the lithotomy position is preferred.
2. Perform the procedure as stated earlier, except for the following: use one hand to spread the labia (Figure 29-37). Alternatively, have an assistant perform this maneuver. When the catheter is placed, it needs to be advanced for only half its length before the balloon is inflated.

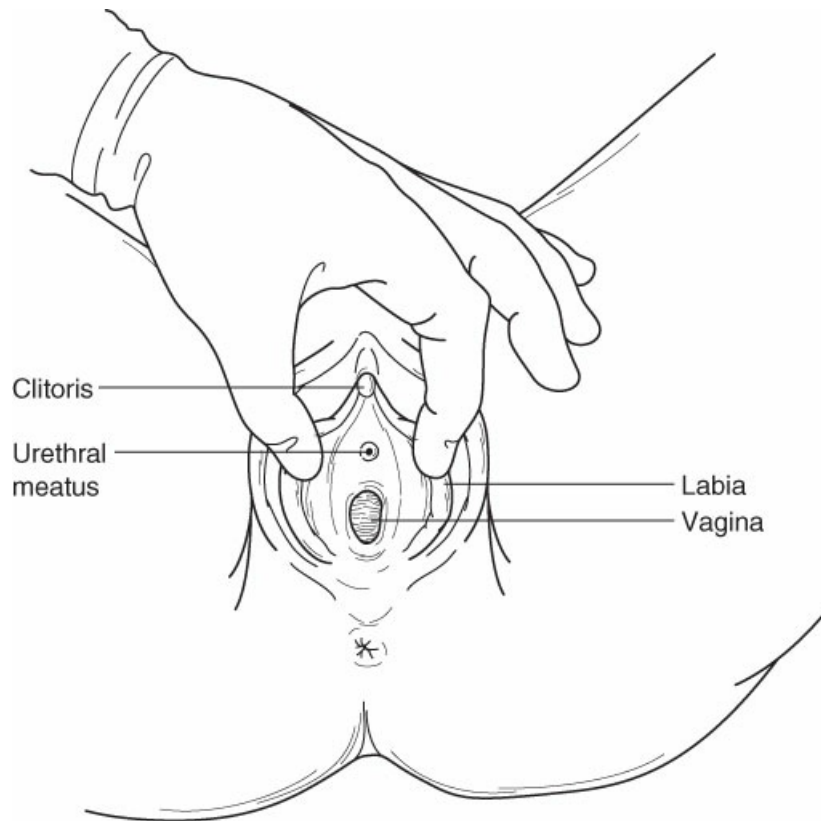

Figure 29-37 Catheterization of the female patient. (From Lawrence PF. *Essentials of Surgical Specialties*. 3rd ed. Philadelphia, PA: Lippincott Williams & Wilkins; 2007.)

Difficulties

The main problem encountered is resistance to passage of the catheter in the male. This commonly occurs at the level of the prostate where the urethra courses upward toward the bladder (Figure 29-38). If the catheter cannot negotiate this curve, it will poke into the median lobe of the prostate. Moreover, enlargement of the lateral lobes of the prostate inhibits efforts to pass the catheter. When resistance is encountered, do not use force because doing so will only cause urethral trauma and false passages. Instead, attempt to overcome the resistance by injecting additional lubricant into the urethra and placing a larger (18 to 20 French) **coudé catheter** (Figure 29-39), which has an upwardly curved tip. As the catheter is advanced, orientation is maintained by keeping the balloon port facing upward. The most important points are never force the catheter in and never inflate the balloon unless the catheter advances all the way in and urine output is seen.

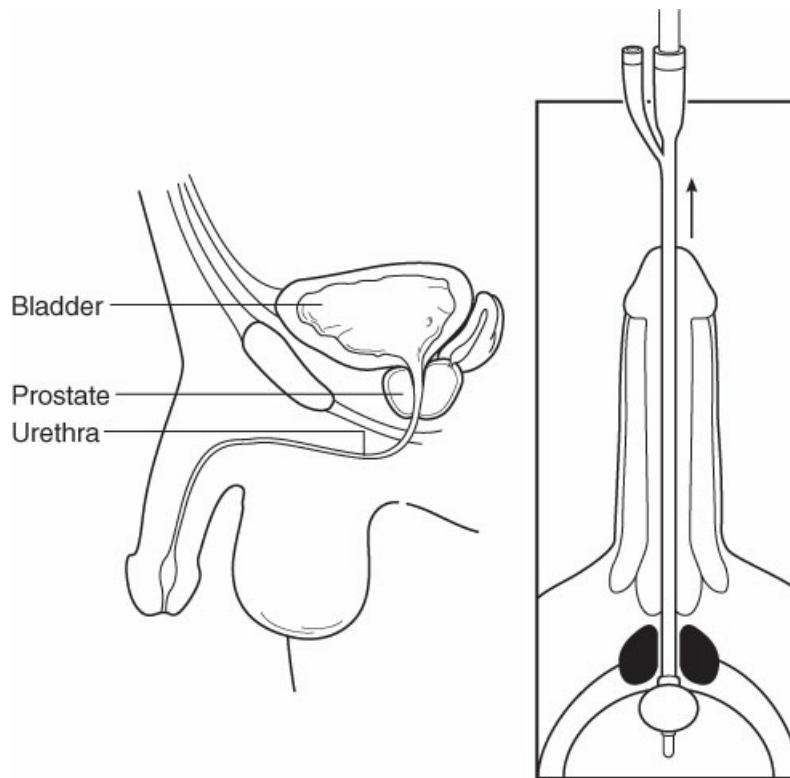

Figure 29-38 Difficulty in passage of the catheter because of the prostate. (From Lawrence PF. *Essentials of Surgical Specialties*. 3rd ed. Philadelphia, PA: Lippincott Williams & Wilkins; 2007.)

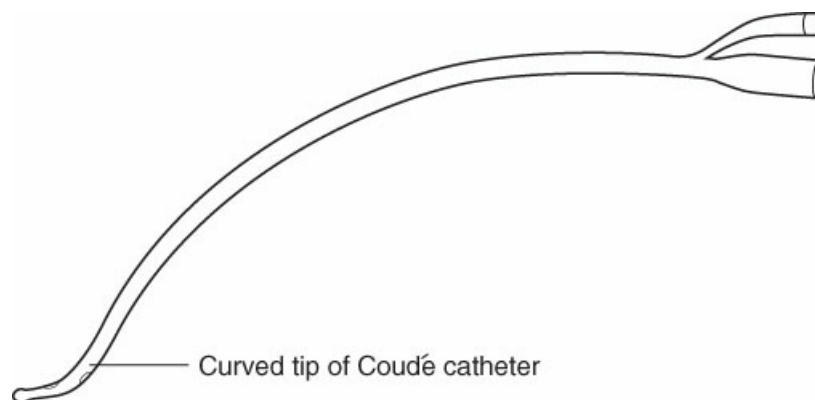

Figure 29-39 Coudé catheter. (From Lawrence PF. *Essentials of Surgical Specialties*. 3rd ed. Philadelphia, PA: Lippincott Williams & Wilkins; 2007.)

If urine output is not seen, the catheter lumen may be temporarily blocked with lubricant. The lubricant usually dissolves within a minute. If urine output is still not seen, irrigate the catheter with 60 mL saline using a catheter-tip syringe (Toomey) without inflating the balloon. Appropriate catheter position is confirmed when saline can be easily instilled and withdrawn without resistance.

A urethral stricture can also cause resistance to catheter passage. At times, a smaller catheter (12 to 14 French) can be placed. However, the urethral lumen in the area of a stricture is often too narrow to permit the passage of a catheter. In such a case, urologic consultation is mandatory.

SUGGESTED READINGS

Coughlin GD, Yaxley JW, Chambers SK, et al. Robot-assisted laparoscopic prostatectomy versus open radical retropubic prostatectomy: 24-month outcomes from a randomised controlled study. *Lancet Oncol.* 2018;19(8):1051-1060.

James ND, Sydes MR, Clarke NW, et al. Systemic therapy for advancing or metastatic prostate cancer (STAMPEDE): a multi-arm, multistage randomized controlled trial. *BJU Int.* 2009;103(4):464-469.

Kaplan SA, Lee JY, Meehan AG, Kusek JW. Long-term treatment with finasteride improves clinical progression of benign prostatic hyperplasia in men with an enlarged versus a smaller prostate: data from the MTOPS trial. *J Urol.* 2011;185(4):1369-1373.

Sample Questions

Questions

Choose the best answer for each question.

1. Which of the following is NOT correct concerning PSA?
 - A. PSA is a serine protease that liquefies postejaculatory semen.
 - B. A high serum-free fraction of PSA is associated with a reduced incidence of prostate cancer.
 - C. An elevated serum PSA is associated with benign and malignant prostate diseases.
 - D. A serum PSA of 0.5 after radical prostatectomy for prostate cancer is considered to be no evidence of disease.
 - E. Serum PSA after successful radiation therapy for prostate cancer should be <1.0.
2. Which of the following patients does NOT require renal imaging for trauma?
 - A. A 7-year-old child with microhematuria after a car accident
 - B. A 40-year-old male with microhematuria and hypotension after motorcycle accident
 - C. A 50-year-old female pedestrian hit by a car with gross hematuria
 - D. A 30-year-old hemodynamically stable male with microhematuria after falling down two steps with no external signs of injury
 - E. A 25-year-old male with microhematuria after a gunshot wound to the left flank area
3. A 35-year-old male develops flank pain and is found to be anemic. There is tenderness to palpation of the right flank area. A CT scan of the abdomen/pelvis is performed showing a 6-cm mass within the right kidney that is composed of macroscopic fat (verified by negative Hounsfield unit measurement). There is evidence of hemorrhage around the mass. No other masses or lymphadenopathy are noted. Which of the following is the diagnosis?
 - A. RCC with hemorrhage
 - B. Angiomyolipoma of the kidney with hemorrhage
 - C. Complex renal cyst
 - D. Simple renal cyst
 - E. Metastatic disease to the kidney

4. Which of the following patients requires immediate treatment to prevent significant illness or death?
- A. A patient with a 3-mm distal ureteral stone and flank pain
 - B. A patient with a 1-cm renal pelvis stone who is asymptomatic
 - C. A patient with a 3-mm ureteral stone, fever, and urine gram stain showing Gram-negative rods
 - D. An asymptomatic patient with a 1-cm ureteral stone.
 - E. A patient with nausea and vomiting due to a 5-mm distal ureteral stone
5. Squamous cell carcinoma of the penis typically metastasizes to which of the following lymph node chains first?
- A. Obturator
 - B. Iliac
 - C. Periaortic
 - D. Pericaval
 - E. Inguinal

Answers and Explanations

1. Answer: D

Serum PSA after radical prostatectomy for prostate cancer should be “undetectable,” which in most labs means <0.05 . Any value above 0.2 is considered to be a recurrence. This is referred to as *biochemical recurrence* if all imaging studies are negative. Serum PSA after radiation therapy should remain very low, such as <1.0 , but will still be “detectable” because the prostate is still intact. A high serum percent-free PSA is associated with a lower incidence of prostate cancer in men with a PSA between 4.0 and 10.0. PSA is specific to prostate tissue, not only to cancerous tissue of the prostate. For more information on this topic, please see the section on Malignant Diseases under the heading Prostate.

2. Answer: D

Adults with microhematuria after blunt renal trauma but no history of a major deceleration injury or hypotension do not necessarily need renal imaging. Children and patients with gross hematuria, hypotension, or a major deceleration injury require evaluation. Patients with penetrating trauma in the area of urologic organs also need evaluation. For more information on this topic, please see the section on Trauma under the heading Kidneys.

3. Answer: B

An angiomyolipoma is usually diagnosed by the characteristic appearance of fat within the lesion on CT scan. Fat is black on CT, and when fat is seen within a renal mass, angiomyolipoma is almost always the diagnosis. RCC is typically heterogenous, solid, fat poor, and enhances with contrast. Simple cysts contain only simple fluid. Complex cysts have septations or calcifications within the cyst. For more information on this topic, please see the section on Benign Neoplasms.

4. Answer: C

Obstructive pyelonephritis is one situation that deserves particular attention. This condition occurs when a patient has an obstructing stone associated with infection of the affected upper urinary tract, causing “pus under pressure”; it is a true urologic emergency. Patients come to the emergency room with flank pain, fever, and infected urine. When a patient has obstructing pyelonephritis, antibiotics alone do not effectively treat the problem. The treatment must include relief of the obstruction, with emergency placement of an internal stent (placed cystoscopically) or a percutaneous nephrostomy. Ureteral stones smaller than 5 mm usually pass spontaneously. Large stones may not pass and require treatment, but are not life-threatening, unless there is obstruction and infection present. For more information on this topic, please see the section on Urinary Stone Disease.

5. Answer: E

The superficial and deep inguinal nodes are often the first involved nodes. Removal of involved nodes can be curative in penile cancer. The next location of spread is often to the pelvic nodes including the iliac and obturator, which carries a very poor prognosis. For more information on this topic, please see the section on Squamous Cell Carcinoma.

Neurosurgery: Diseases of the Nervous System

Isaac Yang

Neurologic surgery is a relatively young specialty field that evolved as a separate discipline from general surgery during the early 1900s. Although often referred to as “brain surgery,” modern practice management surveys reveal that general neurosurgical practice comprises spinal surgery, cranial and cerebrovascular surgery, and peripheral nerve surgery. This chapter will present an overview of neurosurgical diseases and interventions.

CRANIAL AND CEREBROVASCULAR DISEASE

Anatomy and Physiology

Unlike other organs such as liver, lungs, kidneys, and muscles, in which cells are organized into repetitive identical units (e.g., lobules, alveoli, glomeruli), the central nervous system (CNS) is heterogeneous and is hierarchically organized at many different levels. Involuntary motive force for activities such as consciousness, breathing, blood pressure, and heartbeat have intrinsic pacemakers within the brain stem, which is divided into the midbrain, pons, and medulla (see Figures 30-1 and 30-2; shown in Figure 30-12). Voluntary activities including thinking, communicating, motor movements, and behavior have their origin in the lobes of the cerebral hemispheres (frontal, parietal, temporal, and occipital), which send motor efferent and receive sensory afferent signals down through the brain stem and the spinal cord to reach the rest of the body via the cranial and peripheral nerves, as well as the autonomic nervous system. These afferent and efferent connections are modulated and modified by superimposed secondary circuitry from the cerebellum, striatum, subthalamus, and red nucleus. The thalamus serves as a relay station and connection module for afferent primary and all secondary circuitry. Through its control of the pituitary gland, the hypothalamus serves as the source of autonomic tone and impulses, the modulator of body homeostasis (temperature, serum osmolarity), and the master regulator of hormonal levels and temporal rhythms. Knowledge of CNS functional organization and regional specialization, along with a thorough neurologic examination, are the keys to determining the level and location of a CNS lesion.

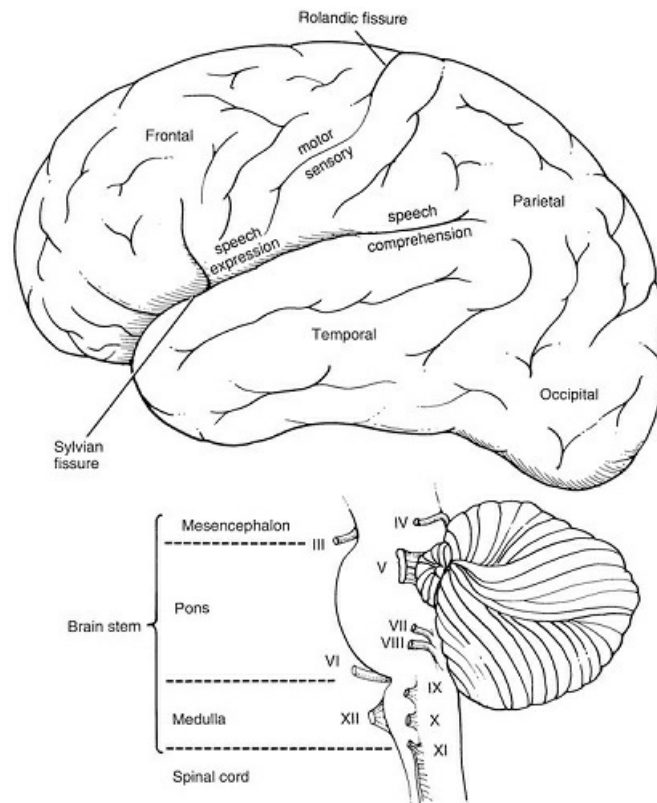

Figure 30-1 Medial aspect of the left side of the brain. The brain stem is displaced caudally for purposes of illustration. (From Lawrence PF. *Essentials of Surgical Specialties*. 3rd ed. Philadelphia, PA: Lippincott Williams & Wilkins; 2007.)

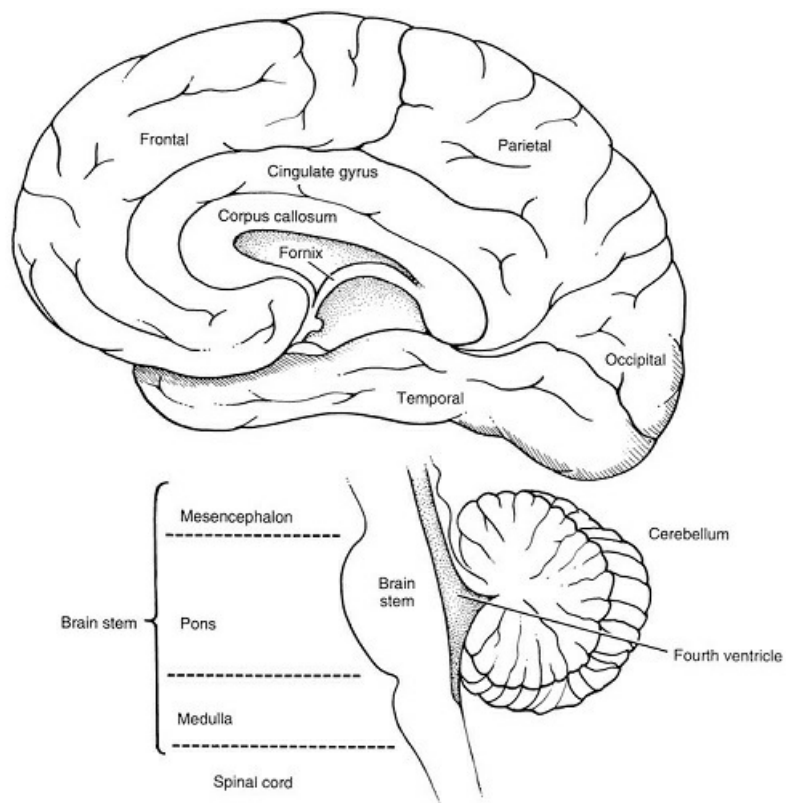

Figure 30-2 Lateral view of the left side of the brain. The brain stem is displaced caudally for purposes of illustration. (From Lawrence PF. *Essentials of Surgical Specialties*. 3rd ed. Philadelphia, PA: Lippincott Williams & Wilkins; 2007.)

The intracranial cavity is divided into two chambers by a fibrous curtain called the “tentorium.” The tentorium has an opening (tentorial incisura) through which the brain stem travels to connect with the cerebral hemispheres. Both cerebral hemispheres occupy the **supratentorial** space. The supratentorial space is divided into two lateral compartments by an incomplete curtain of dura called the “falx cerebri,” which extends the length of the interhemispheric fissure. The hemispheres are composed of an outer cortical layer (gray matter—containing neurons), a middle layer of white matter (containing axons), and an inner mass of gray matter (diencephalon, thalamus, and hypothalamus—containing neurons) (Figures 30-1 to 30-3). The outer cortex is folded into ridges (gyri) separated by fissures (sulci). The frontal lobe, which occupies the anterior cranial fossa, is separated from the parietal lobe by the Rolandic fissure (i.e., central sulcus—see Figure 30-1) and from the temporal lobe, which sits in the temporal bone and the tentorium, by the sylvian fissure (Figure 30-1). The occipital lobe occupies the posterior pole of each hemisphere.

The frontal lobe is the primary source of motor function. Lesions in the posterior portion cause contralateral weakness and hyperreflexia. The primary motor strip lies just in front, and the primary sensory strip just behind, the central sulcus. Lesions of the anterior parietal lobe cause contralateral sensory dysfunction. The visual pathways course from the optic nerves through optic chiasm and tracts to the lateral geniculate body of the thalamus. From there, the white matter connections course through the posterior temporal lobe (Meyer’s loop) and through the parietal lobe to finally end on the primary calcarine cortex in the interhemispheric surface of the occipital lobe. Lesions of the temporal lobe visual pathways lead to a contralateral superior visual field defect (superior quadrantanopsia), lesions of the parietal visual connections cause an inferior visual defect (inferior quadrantanopsia), and lesions of the primary visual cortex cause a contralateral complete visual field defect (hemianopsia).

Although primary motor and sensory functions are symmetrically organized bilaterally, some higher cortical functions are represented only in one hemisphere or the other. Speech dominance is an example. Ninety-five percent of naturally right-handed people have speech located in the left hemisphere, whereas 50% of naturally left-handed people have speech located in the right hemisphere. For left brain–dominant people, lesions of the inferior-lateral left frontal lobe, just above the root of the sylvian fissure (Broca’s area), cause an **expressive (nonfluent) aphasia**. Lesions in the posterior-superior temporal lobe, just below the end of the sylvian fissure (Wernicke’s area), cause loss of speech comprehension and a fluent aphasia consisting of meaningless sounds or words. Lesions of the connection between the two areas lead to a conductive aphasia, in which speech is understood but the patient is unable to repeat the understood phrase. Other examples include calculations, which localize to the right parietal lobe, and pattern recognition and spatial orientation, which localize to the right parietal lobe in left brain–dominant people.

The cortical functions of the four lobes within one hemisphere connect with one another via subcortical white matter tracts oriented anteriorly-posteriorly, including the superior and inferior longitudinal fasciculi. They connect one hemisphere to the other by way of laterally oriented white matter tracts across the corpus callosum, as well as the anterior and posterior commissures. They connect with the brain stem and spinal cord

by way of a condensation of white matter tracts called the “internal capsule” (Figure 3-3; shown in Figure 30-9E), which are oriented in a rostral-caudal direction. The internal capsule passes through the diencephalon between the basal ganglia. The caudate and putamen (striatum) lie laterally and the thalamus medially to the internal capsule (Figure 30-3; shown in Figures 30-9E and 30-10). Even very small vascular lesions in this tight condensation of white matter connections can lead to severe weakness (lacunar strokes).

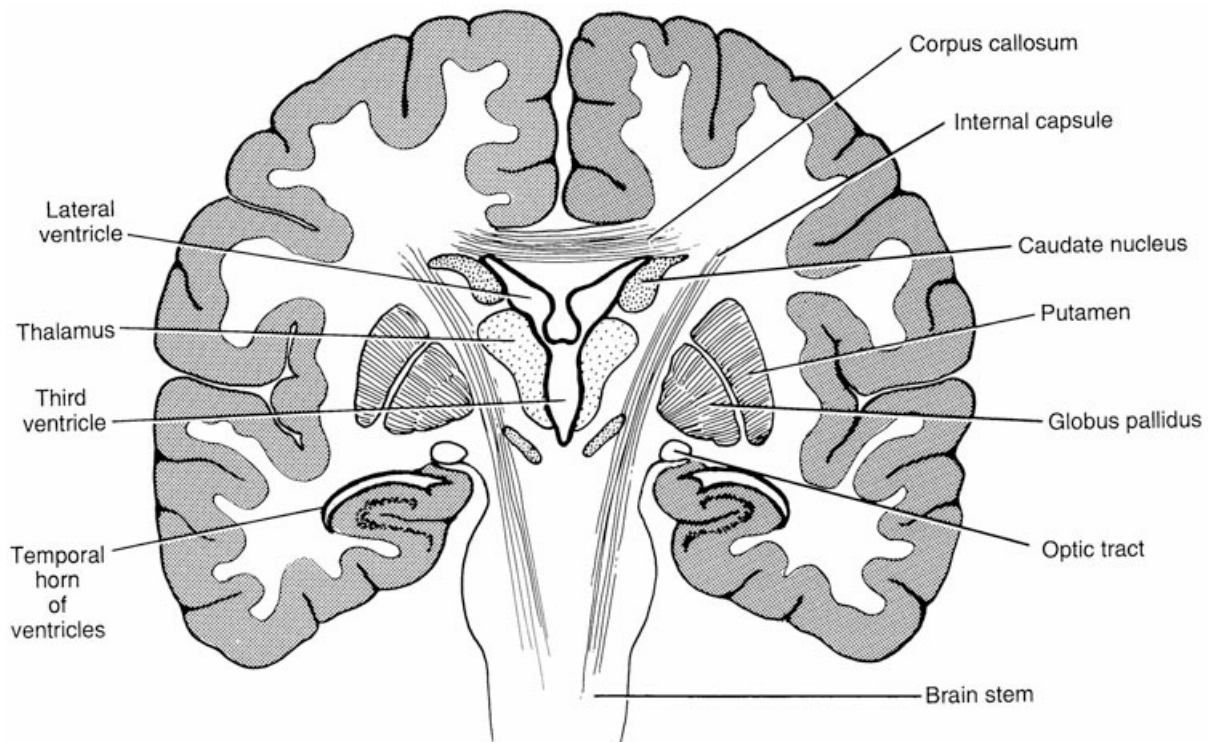

Figure 30-3 Coronal section of the brain showing the gray matter (*stippled*). (From Lawrence PF. *Essentials of Surgical Specialties*. 3rd ed. Philadelphia, PA: Lippincott Williams & Wilkins; 2007.)

The infratentorial compartment of the cranium (the **posterior fossa**) contains the brain stem and the cerebellum. The brain stem connects inferiorly with the spinal cord by way of an opening in the skull called the “foramen magnum.” The cerebellum lies on the back of the brain stem like a papoose and connects with the brain stem by way of three axially oriented white matter tracts on each side (the superior, middle, and inferior cerebellar peduncles, respectively—Figure 30-1; shown in Figure 30-12). The cerebellum is involved with modulation and coordination of motor movements by means of inhibitory modulatory inputs. The paired lateral hemispheres control the limbs, and lesions here lead to dysmetria. The central vermis controls the axial musculature, and lesions here cause ataxia. The inferior tonsils, as well as the inferior-lateral flocculus and nodulus, control vestibular-ocular coordination, and lesions here cause nystagmus.

The brain stem is divided into a dorsal component (tectum) that contains the reticular formation, cranial nerve nuclei, and lemniscal sensory tracts. The level of lesions in the brain stem can be determined from the level of cranial nerve involvement. Cranial nerves III and IV arise from the midbrain. Cranial nerves V, VI, VII, and VIII come from the pons. Cranial nerves IX, X, XI, and XII arise from the medulla (see Figure 30-2). All cranial nerves exit the brain stem ventral-laterally except for the fourth cranial nerve, which exits dorsally. The reticular formation of the brain stem controls respiration, heart rate, blood pressure, and

consciousness.

Blood Supply

The brain receives 20% of the stroke volume of each heartbeat. Four major blood vessels course through the neck from the apical chest vessels to supply the brain. The two common carotid arteries divide at the carotid bifurcation into the internal carotid artery (ICA) and external carotid artery (ECA). The ECA supplies blood to the face, the scalp, and the meningeal covering of the brain by way of several terminal arteries, including the middle meningeal artery (MMA). The major ECA scalp terminal branches are the superficial temporal artery (STA) coursing just in front of the ear and the occipital artery coursing just behind the ear. The ICA courses through the petrous canal of the skull base to the cavernous sinus located on either side of the pituitary gland. It supplies the ophthalmic branch to the orbit and then penetrates the dura covering of the brain. The carotid system supplies 80% of the blood supply to the brain, with each ICA supplying approximately 40%. The two vertebral arteries (VA) together supply 20% of the brain's blood volume. The VAs enter the transverse foramen of the cervical vertebra at C6 and segmentally course through each transverse foramen all the way up through C2. They penetrate the dura between the arch of C1 and the posterior-lateral rim of the foramen magnum. The VA is susceptible to injury (dissection or occlusion, with subsequent ischemia or embolization) with sudden spinal movements or with spine fractures involving the transverse foramen.

The posterior fossa is the only location in the human body where vessels (in this case the VAs), instead of branching as they extend further from the heart, join to form a single distal posterior circulation artery, the basilar artery (BA). Before joining to form the BA, each VA gives off a posterior inferior cerebellar artery (PICA), which supplies the lateral medulla and the inferior-lateral cerebellum. At the mid pons level, the BA gives off bilateral anterior-inferior cerebellar arteries, which supply the lateral pons and cerebellum. Near its terminus, the BA gives off bilateral superior cerebellar arteries, which supply the lateral brain stem and the superior and superior-lateral cerebellum. The BA ends in a bifurcation consisting of the initial segments of the posterior cerebral arteries (PCA), which supply the inferior temporal lobe, the occipital lobe, and the posterior-medial parietal lobe.

The ICAs give off posteriorly coursing posterior communicating arteries (pCom A) on each side, which join with the PCAs at the level of the midbrain. They then continue, bifurcating into the middle cerebral artery (MCA) and the anterior cerebral arteries (ACA). The ACAs course medially under the frontal lobes and connect with each other by way of an anterior communicating artery (aCom A), before continuing up the interhemispheric fissure to supply the frontal pole and the medial frontal and medial anterior parietal lobes. The MCA courses up the sylvian fissure to supply the whole lateral portion of the frontal, temporal, and parietal lobes. Because it carries the largest volume of blood flow and supplies the largest volume of brain, the MCA distribution is the most common one to receive a vascular embolus (embolic stroke or metastatic brain tumor). Normal, average, mixed cortical cerebral blood flow (CBF) to the brain is 55 mL/100 g/minute (SD $\pm$ 12); white matter values are approximately 22 mL/100 g/minute.

The base of the brain in the arachnoid cisterns contains a unique collateral supply system called the "circle of Willis." It consists of the ICA, the first segments of both ACAs, the aCom A, both pCom As, and the first segments of both PCAs. These segments connect in a geometric pentagon, with the short aCom A segment constituting the blunted apex. Through the circle of Willis, any one ICA and one VA could theoretically

supply blood to any area of the brain. In reality, the circle of Willis is quite variable in integrity and symmetry, and even angiographic demonstration of an intact ring does not guarantee adequate collateral potential. Only 75% to 80% of people will tolerate the sudden loss or occlusion of one ICA without stroke. Five percent will become symptomatic within 5 to 15 minutes of occlusion from flow-related ischemia, and 15% to 20% will initially be asymptomatic, but will have marginal reserves that carry a high risk of delayed stroke with any subsequent episode of dehydration or hypotension.

Venous drainage of the brain has both deep and superficial components. Deep in the brain, the two paired thalamostriate and intracerebral veins drain the diencephalon and join the two basal veins of Rosenthal, which drain the upper brain stem to form the single, short, and deep vein of Galen. The inferior sagittal sinus, which runs along the inferior edge of the falx cerebri dural reflection separating the hemispheres, joins the vein of Galen. Here, the falx joins the tentorium to form the straight sinus. The straight sinus runs along the falx-tentorium insertion to join the torcula. Superficially, the sylvian vein (the vein of Labbé), coursing in the sylvian fissure, drains the brain. This vein runs from the top of the sylvian fissure down along the posterior-lateral aspect of the temporal lobe to join the transverse sinus. The vein of Trolard runs upward from the top of the sylvian fissure along the central sulcus to join the sagittal sinus.

Multiple smaller lateral cortical veins run upward to join the sagittal sinus by bridging across the subarachnoid space to the dura. These “bridging veins” are particularly prone to tearing with lateral shear forces. They are a major source of both acute traumatic and spontaneous chronic subdural hematomas. Ultimately, the sagittal sinus flows back to join the two transverse sinuses, along with the straight sinus at a junction called the “torcula.” The two transverse sinuses then flow laterally to join the sigmoid sinuses behind each ear, which then flow down to finally become the internal jugular veins bilaterally.

Cerebrospinal Fluid Circulation

Cerebrospinal fluid (CSF) performs a structural and cushioning role; it also forms a second circulation for the brain, helping maintain and regulate cerebral and systemic homeostasis. It is produced by choroid plexus in an energy-dependent, carbonic anhydrase-dependent, active process at the rate of 0.3 mL/minute (totaling 432 mL/day). Because the total volume of CSF in the cranium and spinal canal is approximately 150 mL, this means that the total volume of CSF is completely replaced 3 times per day.

The cerebral hemispheres contain paired lateral ventricles that form the internal core of all four lobes. They form a large medial-leaning C with a posterior extension into the occipital lobe (occipital horn). The two lateral ventricles drain into a single midline third ventricle, which lies between the two diencephalons just above the midbrain by way of the paired foramen of Monroe (Figure 30-4). The third ventricle drains through the midbrain by way of the single narrow aqueduct of Sylvius to join the fourth ventricle, which lies in the posterior fossa between the brainstem in front and the cerebellum behind. Fluid then exits the ventricular system either by way of the single medial foramen of Magendie (located between the paired tonsils of the cerebellum), draining into the cisterna magna, or laterally via two foramina of Luschka, draining into the cerebellopontine angle on either side. The CSF flows down the spinal canal, under the brain through the basal arachnoid cisterns, and over the convexity of the brain in the subarachnoid space. It is absorbed into the venous system at the dural venous sinuses by way of arachnoid villi.

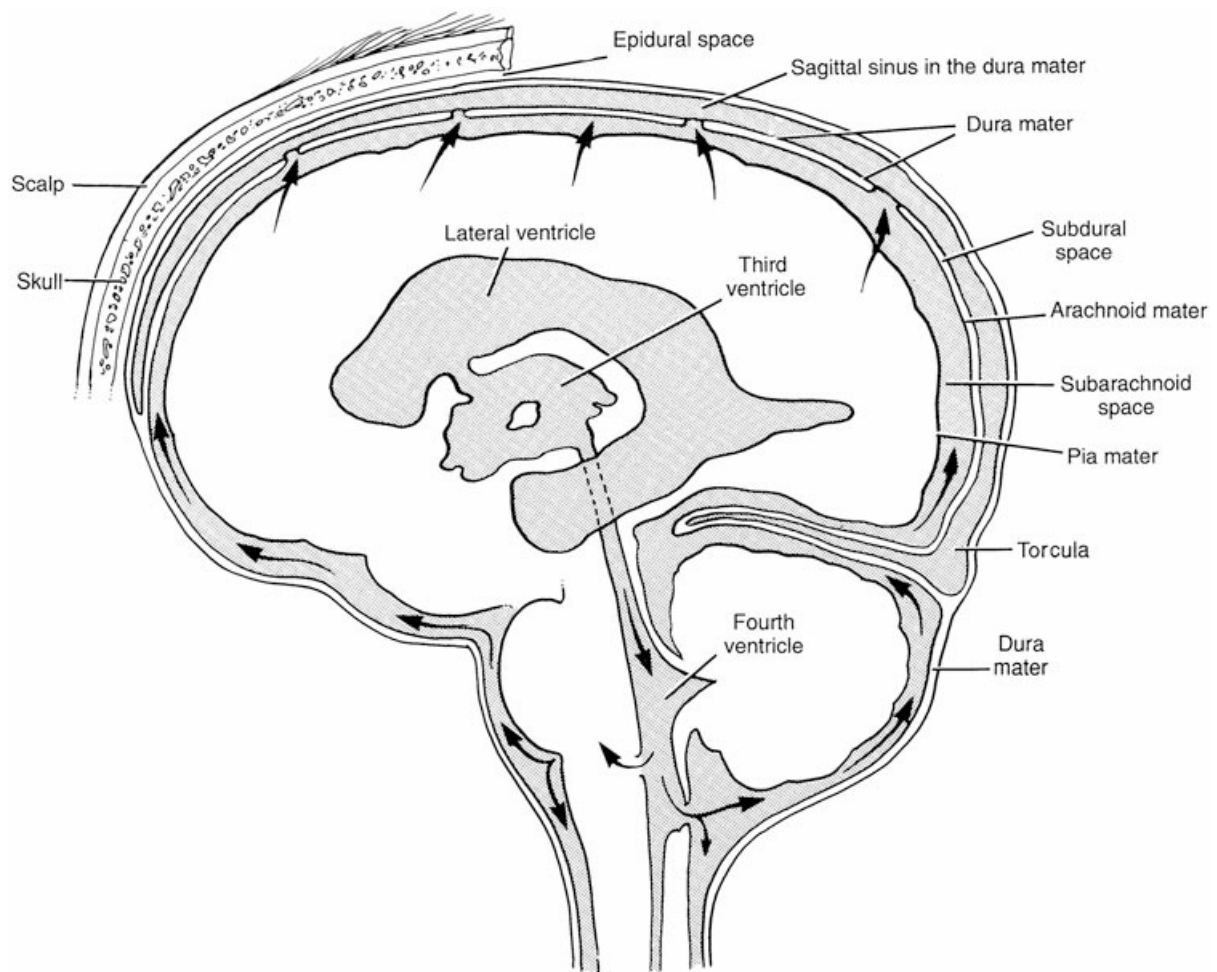

Figure 30-4 Circulation of the cerebrospinal fluid. (From Lawrence PF. *Essentials of Surgical Specialties*. 3rd ed. Philadelphia, PA: Lippincott Williams & Wilkins; 2007.)

Intracranial Pressure, Cerebral Perfusion Pressure, Cerebral Autoregulation, and Brain Herniation

The skull is a closed, rigid chamber with both fixed and variable content volumes. Under normal conditions, the cranial cavity contains only brain, CSF, and blood. Normal intracranial pressure (ICP) in an adult is <10 to 15 cm of H₂O (14 to 20 mm Hg). In children, before skull growth-plate fusion, it is much lower. According to the Monroe-Kellie hypothesis, in a fixed, enclosed space, adding additional masses to the fixed volume (e.g., blood clots, swollen contusions, tumors, large strokes, excess CSF) will lead to stable intracranial pressure only so long as the buffering capacity of increased CSF absorption can keep up. At some point, this buffering capacity is saturated, and at this point, even small extra-volume increases will lead to very large increases in ICP. Indeed, ICP will rise exponentially with additional volume increases from this point onward.

The brain volume is fixed in both the supratentorial and infratentorial compartments. It is also fixed in each lateral compartment of the supratentorial space (separated by the falx cerebri). The CSF volume is relatively fixed, with only small increases in CSF absorption possible by increasing the pressure gradient across the arachnoid villi–dural sinus interface. The blood volume is the most variable of the three because elevated ICP can prevent inflow of blood into the cranial cavity. It is, therefore, the most susceptible to pathologic derangement resulting from conditions that raise ICP, with the potential for secondary ischemic injury to the brain. Cerebral perfusion pressure (CPP) is the difference between mean systemic arterial pressure (MAP)

and ICP ($CPP = MAP - ICP$). Normal CPP is >50 mm Hg (usually in the range of 55 to 65 mm Hg). In general, when CPP falls below 45 mm Hg, the brain is at risk for developing areas of reduced CBF, depending on local-regional conditions for the area of brain at risk.

Cerebral autoregulation is a vasoconstriction-dilatation compensation mechanism that normally keeps CBF constant over a wide range of blood pressures (MAP 40 to 140 mm Hg). In addition to the actual CBF, the arterial level of CO_2 is the second main arbiter of the degree of cerebral vascular tone (vasoconstriction with low levels of CO_2 and vasodilatation with high levels). Intracranial pressure can be lowered by hyperventilating the patient and lowering arterial CO_2 , but only at the expense of lowering CBF to a brain that may be very susceptible to secondary injury with any further ischemia. With brain injury from trauma or ischemia, autoregulation can be disrupted in local regions of the brain, and with repeated or prolonged elevations of CPP, autoregulation can fail throughout the brain. When this occurs, CBF is dependent on CPP in a linear manner.

A hernia is the physical displacement of tissue from one compartment into another caused by a pressure gradient across the opening between the chambers in question. Because the cranium has several compartments, several types of herniation are possible, including the following: (a) transtentorial herniation (tissue moving downward from the supratentorial space through the tentorial incisura into the infratentorial space); (b) tonsillar or downward herniation (tissue moving from the posterior fossa through the foramen magnum); (c) subfalcine herniation (tissue moving from one side of the supratentorial space to the other under the falx cerebri); (d) upward central herniation (tissue moving upward from the infratentorial space through the tentorial incisura into the supratentorial space); and (e) herniation of tissue outside the skull through a craniotomy or traumatic skull defect. With herniation syndromes, it is the physical mass effect from the herniating tissue pressing on the tissue in the recipient compartment that causes dysfunction and damage. High ICP alone will not lead to herniation so long as the pressures are equal across compartments. Patients with pseudotumor cerebri routinely exhibit ICPs in the 20 to 30 cm H_2O range without herniation because the pressures are equal across all compartments.

Evaluation

The Neurologic Examination

An organized and systematic approach to the neurologic examination is the best way to ensure thoroughness. The examination should include assessment of the following: (a) mental status, (b) cranial nerves, (c) cerebellar function, (d) motor and reflex function, and (e) sensory function. Initial elective evaluations require detail and depth in each portion.

Mental status examination includes an assessment of the level of consciousness; orientation to person, place, and time; speech comprehension and expression (best tested with repetition of phrases); immediate and short-term memory; mental arithmetic; writing; and drawing. Descriptions should include the specifics of both stimulus attempted and the response obtained. For patients with head injury, the Glasgow Coma Scale (GCS) with scores extending from 3 to 15 is very useful and has been verified for reproducibility and interobserver variability (Table 30-1). A patient with a score of 8 or less is considered to be comatose. For nontrauma patients, a useful objective and quantifiable format is the Mini-Mental Status Examination (Table 30-2).

TABLE 30-1 Glasgow Coma Scale

Activity	Score
Eye opening	
Spontaneous	E4
To speech	3
To pain	2
Nil	1
Best motor response	
Obeys	M6
Localizes	5
Withdraws	4
Abnormal flexion	3
Extensor response	2
Nil	1
Verbal response	
Oriented	V5
Confused conversation	4
Inappropriate words	3
Incomprehensible sounds	2
Nil	1

Glasgow Coma Scale score (E + M + V) = 3 to 15.

TABLE 30-2 Mini-Mental Status Exam

Maximum Score	Score	Mini-Mental State
Orientation		
5	()	What is the (year) (season) (date) (day) (month)?
5	()	Where are we: (state) (county) (town) (hospital) (floor)?
Registration		
3	()	Name three objects: allow 1 s to say each. Then ask the patient all three after you have said them. Give 1 point for each correct answer. Then repeat them until the patient has learned all three. Count trials and record.
Attention and calculation		
5	()	Count by serial 7s. Give 1 point for each correct answer. Stop after five answers. Alternatively, spell "world" backwards.

Recall		
3	()	Ask for the three objects named earlier. Give 1 point for each correct answer.
Language		
9	()	Name a pencil and a watch (2 points).
		Repeat the following: "No ifs, ands, or buts" (1 point).
		Follow a three-stage command: "Take a paper in your right hand, fold it in half, and put it on the floor" (1 point).
		Read and obey the following: "Close your eyes" (1 point).
		Write a sentence (1 point).
		Copy a design (1 point).
30	—	Total score

Assess the level of consciousness along a continuum.

Olfaction is tested in conscious and cooperative patients in each nostril separately with a nonvolatile, nonirritating odor (e.g., coffee grounds, cinnamon, vanilla). Eyes are checked for pupil size, shape, and reactivity; fullness of visual fields; the presence of atrophy, papilledema, or hemorrhages on fundusoscopic examination; ptosis of the eyelids; fullness and absence of diplopia on extraocular movements (EOMs); and the presence or absence of nystagmus. Trigeminal nerve examination includes testing facial sensation in all three trigeminal divisions, symmetry of the muscles of mastication, and the presence and symmetry of corneal reflex. Facial nerve testing includes distinguishing between peripheral cranial nerve weakness (all branches) and central CNS upper motor neuron weakness (weakness limited to the mid and lower face). Hearing can be tested with a 712-Hz tuning fork for both bone conduction symmetry (midline—Weber test) and an air–bone conduction gap on either side (mastoid tip vs. ear canal—Rinne’s test). In an unconscious patient, vestibular function can be assessed with the oculoccephalic reflex (“doll’s eyes”) or caloric testing. In a normal state, rotating the head suddenly from side to side leads to the eyes maintaining a straight-ahead gaze. If they move with the rotation of the head, then they have an abnormal oculoccephalic reflex. With caloric testing, cold water irrigated through a small tube in one ear canal, with the patient’s head elevated 30 degrees, depresses vestibular function of that ear, permitting unopposed function of the opposite ear and conjugate deviation of the eyes toward the irrigated ear. The absence of response is pathologic. Glossopharyngeal function is tested by both symmetry of the uvula with palate elevation and gag reflex on either side. In patients who are intubated, vagal nerve function can be tested by the presence of cough reflex to deep tracheal suctioning. Shoulder shrug symmetry and tongue protrusion symmetry assess cranial nerve XI and XII function, respectively.

Cerebellar function testing includes stance and gait assessment, stability of stance with eyes closed and arms extended (Romberg’s sign), as well as appendicular assessments for dysmetria (finger-to-nose with eyes closed) and dysidiadochokinesia (finger-nose-finger with eyes open and changing target positions). The cerebellum does not function in isolation. Thus, abnormal gait can also be seen with motor hemiparesis, and nystagmus or poor balance can also indicate vestibular dysfunction.

Motor assessment in conscious patients includes an analysis of the symmetry of muscle bulk and tone as well as muscle strength on a scale of 0 to 5. Zero means no palpable muscle contraction, whereas 5 is normal strength. Three means strength enough to resist gravity but no additional resistance. Two and four are any assessment between 0 and 3 or between 3 and 5. In patients with altered consciousness, motor response is assessed in response to stimuli (localization, purposeful coordination, symmetry of response). A pathologic flexor response (**decorticate**) must be distinguished from a pathologic extensor response (**decerebrate**). Reflexes are rated on a scale of 0 to 4. Zero is absent reflexes, 1 is a weak reflex, and 2 is a normal reflex. Three is an overly active reflex with up to 1 to 3 beats of clonus. Four is a reflex associated with more sustained clonus. Pathologic reflexes associated with upper motor neuron lesions include extensor plantar responses (**Babinski reflex**), finger flexion response with sudden flexion of the distal interphalangeal joint (**Hoffmann response**), and ankle clonus.

Sensory examination includes both the spinothalamic pathway (pain–pin response) and the lemniscal pathway (joint position sense and symmetry of vibration sensation). Testing for pronator drift (Barrés sign—arms extended, palms up with fingers spread, with eyes closed) is a rapid way to test for both asymmetry of motor strength and integrity of joint position sense. A pathologic response includes both unilateral pronation and asymmetrically dropping one arm.

For supratentorial cerebral lesions, bilateral symmetry of examination takes on paramount importance, and “lateralizing signs” (either motor, reflex, or sensory) are key findings assisting in hemispheric localization. For brain stem lesions, the level of cranial nerve involvement and the presence of decorticate or decerebrate posturing in comatose patients are critical for localizing the level of the lesion. For cerebellar lesions, lateral asymmetry of findings for hemispheric lesions and defining truncal versus appendicular findings is critical for distinguishing midline vermis versus lateral hemispheric lesions. Coma (GCS score ≤ 8) occurs only with diencephalic or brain stem reticular activating system dysfunction, or with global, bilateral, and diffuse cortical dysfunction.

Brain Death

Brain death is a legal definition of death that recognizes an irreversible physiologic state in which the brain has no function, but heartbeat and blood pressure are maintained. The determination is best made by a neurologist or neurosurgeon. At the time of examination, there should be no evidence of significant hypothermia or potential pharmacologic cause of CNS suppression. Brain stem reflexes (pupillary, corneal, oculovestibular, caloric, gag, and respiratory) should be absent. There should be no response to trigeminal painful stimuli and no more than local motor responses (spinal) to body or limb stimulation. Disconnection of the respirator to test for the absence of spontaneous respiration is essential. This determination is carried out after a period of ventilation that allows the PCO_2 to normalize. When the respirator is disconnected, adequate, steady flow of oxygen is delivered through a catheter that is introduced well down the endotracheal tube. The patient is observed for absence of spontaneous respirations. The determination is carried out until the arterial PCO_2 is >59 mm Hg.

Laboratory tests (electroencephalographic silence; cerebral radionuclide brain scans, cerebral angiography, or possibly, transcranial Doppler confirmation of absent CBF) are usually considered optional, unless hypotension occurs and forces discontinuation of apnea testing. Usually, two complete examinations, which

are separated in time and show no evidence of brain activity by the previously described criteria, are performed by licensed physicians before the patient is pronounced dead.

Lumbar Puncture

The CSF is a separate homeostatically regulated physiologic fluid that is unique to the CNS. Laboratory evaluation of CSF is just as important as systemic blood work in evaluating patients with CNS pathology. It is usually accessed by means of a lumbar puncture (LP) at either L4–L5 or L5–S1. At these levels, there is less risk of spinal cord injury, because only the cauda equina lies in the thecal sac at these levels. An LP can give a diagnostic opening pressure, which will be elevated in cases of pseudotumor cerebri, CNS infection, or high ICP from mass lesion. Standard CSF examination includes measurement of glucose level (lowered in the setting of infection), protein level (elevated in many pathologic settings), Gram stain and culture (infection), and cell count (both white cell and red cell). In the emergency room, if community-acquired and potentially infectious meningitis is suspected, the CSF can be screened for antigens to the common community-acquired infectious meningitis agents. The CSF cell count assessment is particularly important. Although white cells will be elevated (>5) in the setting of many infections, a neutrophil predominance suggests a bacterial process, whereas a mononuclear predominance suggests a viral, fungal, or noninfectious inflammatory condition. An elevated CSF red blood cell (RBC) count may be the only indication that a patient has had a subarachnoid hemorrhage (SAH). Computed Tomography (CT) scans are only 90% sensitive for SAH in the acute setting, but a CT scan, coupled with an LP, increases sensitivity to approximately 98%. It is important in this setting to send both the first and fourth tubes of fluid sample for cell count, because a high RBC count in the first tube that clears by the fourth tube suggests a traumatic LP rather than an SAH. The CSF should also be assessed for xanthochromia (straw color), which indicates a prior SAH (minimum 2 to 3 days previously) with subsequent RBC lysis, a high protein content, or both.

Neuroimaging

In 1976, CT revolutionized the ability to see directly brain lesions and brain and skull anatomy. Magnetic resonance imaging (MRI) followed in the late 1980s, offering even better resolution of CNS tissue. Few medical disciplines are as critically dependent on imaging for achieving best clinical practice benchmarks as neurosurgery is. Neurosurgeons are experienced at interpreting CT and MRI neuroimages and usually work closely with their affiliated neuroradiologist(s).

Currently, nuclear brain scans are rarely performed. The exceptions are to distinguish recurrent primary malignant brain tumor from radiation necrosis after a course of radiation therapy and to trace the flow of CSF after injection of a tracer by LP or CSF device injection.

Cerebral Angiography, Embolization, Thrombolysis, and Embolectomy

Although MR angiography and CT angiography are less invasive and can usually be obtained more quickly, nothing compares with cerebral angiography for detailed resolution of CNS vascular anatomy and definition of CNS vascular lesions. Such lesions include cerebral aneurysm, arteriovenous malformation (AVM), arteriovenous fistula, and arterial embolus. Originally performed by direct needle stick of the cervical common carotid artery (CCA) and vertebral artery (VA), it is now routinely performed by catheters introduced into the femoral artery in the groin and navigated cephalad. Diagnostic cerebral angiography is a very powerful tool;

however, it is an invasive test and carries an approximately 1% risk of stroke for anterior circulation assessment, increasing to a 1% to 3% stroke risk for posterior circulation assessment. Diagnostic cerebral angiography can be used to visualize CNS lesions and to assess collateral circulation by assessing the status of the circle of Willis. It can also be used to perform a temporary balloon test occlusion of an artery while the patient is assessed clinically, electrophysiologically, or with CBF imaging.

Cerebral angiography can even be used therapeutically. Endovascular embolization of CNS vascular lesions (e.g., aneurysms and AVMs) was developed by neurosurgeons and is currently performed by both endovascular neurosurgeons and interventional radiologists. With endovascular access, selected cases of aneurysms can now be partially or completely occluded by either coil embolization or glue casting. Some AVMs and vascular tumors can now be temporarily (in preparation for microsurgical excision) or permanently embolized with resorbable particles, permanent coils, or casting glue. Endovascular applications of treatment for cerebrovascular disease have now expanded to include angioplasty and stenting for cervical and intracranial carotid, VA disease, and arterial dissections. Intraluminal chemical and mechanical cerebral angioplasty for post-SAH vasospasm, catheter-directed chemical thrombolysis, and endovascular embolus retrieval for stroke are also frequently performed.

CT Scanning

CT scans are the study of choice for neurosurgical emergencies, because they are readily available at most hospitals (even after hours), can be obtained very quickly, and provide a wealth of important information for emergent decision making. They can show bone more clearly than MRI and therefore are excellent when used in evaluating cases for skull fracture. They are very sensitive for detecting acute blood (which appears white), and are, therefore, useful in assessing patients for SAH, intraparenchymal hemorrhage (IPH), hemorrhagic stroke, spontaneous or posttraumatic extra-axial blood clot (**epidural** or **subdural hematoma**), or traumatic contusion. They show the ventricular system very well (hypodense) and thus aid in detecting communicating or obstructive hydrocephalus. They can show differentiation between ventricular system displacement and a space-occupying mass lesion. They are useful in detecting abnormal calcium deposits in a blood vessel or brain mass. They are moderately sensitive for detecting swelling or vasogenic edema surrounding a pathologic lesion. CT scan disadvantages include poorer resolution of parenchymal brain structures than MR scanning, less sensitivity for identifying brain tumors (even with intravenous contrast agents), and an inability to show an acute stroke (hypodensity can take 12 to 36 hours to develop on CT scans). Administration of iodine-based intravenous contrast dye improves the sensitivity of the CT scan for detecting brain tumors and areas of focal infection. Administration of dye into the CSF (CT cisternography) improves its ability to show lesions in the CSF compartments and detect CSF leaks. The development of CT angiography has been a major step forward in assessing suspected SAH for the presence of an aneurysm without the time delay and risks of more invasive cerebral angiography. CT angiography at many centers has now become so good that in some cases neurosurgeons are able to take patients directly to the operating room to clip an aneurysm microsurgically without ever performing a preoperative cerebral angiogram.

Magnetic Resonance Imaging

MRI scans do not show bone well and are thus inferior to CT scanning for assessing patients for fractures or osseous involvement of tumors or infection. Although MRI is very sensitive for detecting subacute or chronic

bleeding, it is relatively insensitive compared with CT scanning for detecting acute bleeding and is, therefore, not the best study for ruling out acute hemorrhage or assessing acute head trauma.

MR scanning provides the best resolution of intracranial soft tissue. Gray matter, white matter distinctions, deep gray matter structures, major cerebral vessels, the meninges, the ventricular lining, and even cranial nerves are very well shown. Flow-attenuated inversion-recover sequences and long time-to-response (TR), or “T2-weighted,” sequences provide excellent sensitivity to even small amounts of vasogenic cerebral edema or demyelination. Gradient response sequences with long TRs provide very good sensitivity to even small amounts of deposited extracellular blood products. Administration of contrast leads to significant improvements in sensitivity over contrast CT scanning for detecting meningeal, ventricular, or cranial nerve pathology, as well as brain tumors and areas of cerebritis and abscess. MRI diffusion studies can almost immediately detect the early cytotoxic edema associated with a stroke, well before the area becomes hypodense on CT scan. As a result, MRI scanning has become the diagnostic procedure of choice for both neuro-oncology and stroke neurology and for assessing patients for inflammatory lesions and multiple sclerosis. MR angiography also serves as an excellent noninvasive screening tool without iodine dye load for assessing patients for cerebral aneurysm, AVM, atherosclerotic cerebrovascular disease (both cervical and intracranial), and vascular dissection.

Further advances in MRI are rapidly being made and have exciting potential for clinical neuroscience. High-field 3-tesla magnets have increased soft tissue resolution still further while allowing the high signal-to-noise ratios necessary to perform metabolic tissue sampling through single- and multivoxel MR spectroscopy (MRS). MRS is an excellent technique for distinguishing a mass lesion from tumor, radiation necrosis, infarction, or infection. It can also assess the likelihood of tumor invasion beyond imaging apparent tumor borders into surrounding normally appearing brain. Functional MR can localize sensory and motor speech areas as well as primary motor strip and determine their relationship and degree of direct involvement versus displacement in regard to adjacent mass lesions. Diffusion tensor imaging is a way of mapping the major CNS white matter association tracts (corpus callosum, side to side, superior and inferior longitudinal fasciculus, anterior-to-posterior, and the primary motor and sensory long tracts, rostral-to-caudal). It does this by detecting the integrity of selective movement of water within the parallel-oriented cleavage planes along these white matter tract connections. It has the potential for determining whether a mass lesion has invaded and disrupted these cleavage planes within the relevant tracts or merely compressed or displaced them (and if so, demonstrate where they are located relative to the lesion in question). All of this information is very important for clinical decision making and preoperative surgical planning.

Head Injury

Head injury is very common. In the United States, approximately 2 million people every year suffer a head injury and approximately 150,000 people per year become comatose from head injury. Annually, head injury accounts for approximately 1% to 2% of all deaths in the United States, 25% of all trauma-related deaths, and up to 60% of all motor vehicle-related deaths. Head injuries can be acute, subacute, or chronic. Acute head injuries include scalp lacerations, contusions, and abrasions, skull fractures (basal and cranial vault), CSF leakage, extraparenchymal hematomas (subdural and epidural hematomas), brain contusions and intraparenchymal hematomas, traumatic arterial dissection leading to SAH or stroke, and axonal connection

shear injuries. Subacute and chronic problems include postconcussive syndrome, chronic subdural hematomas, persistent CSF leak, growing skull fracture, arteriovenous fistulae, infection from retained foreign body, hydrocephalus, posttraumatic epilepsy, and permanent cognitive and neurologic deficits.

Evaluation of Acute Injuries

Evaluation of an acutely head injured patient begins with a primary survey that focuses on the ABCs (airway, breathing, and circulation). Neurologic examination is not reliable or predictive until the patient has been stabilized from the standpoint of ventilation, hypoxemia, and circulatory shock. Careful note should be taken of the need to administer pharmacologic paralytic agents or sedatives during initial resuscitation, because these will significantly affect neurologic assessment. The neurologic assessment begins with a rapid initial survey that determines the patient's GCS score (see Table 30-2), pupillary response, and the symmetry of motor and papillary findings on either side. The degree of impairment and the presence or absence of pending herniation syndrome determines the need to proceed immediately to CT scan for head examination versus the ability to proceed with a secondary neurologic survey before the CT scan. Often, portions outlined in this paragraph are assessed simultaneously or in parallel to save time and expedite the logistics of transport and imaging acquisition. If the patient has a GCS score of 12 or less, the operating room and anesthesiologist should probably be notified to be standing by for possible emergent craniotomy or ICP monitoring procedure.

During the secondary neurologic survey, a careful history from the emergency medical technicians is desirable. The mechanism of injury provides valuable information regarding associated injuries and severity of force transmission to the patient. Whether the patient had a safety belt on, whether the airbag deployed, the structural state of the car, the location the patient was found in the car, and whether the patient was ejected from the car (if the incident was a motor vehicle accident) are all very useful information. Knowing whether the patient had a predisposing medical event (e.g., myocardial infarction, drug ingestion) and whether there was a period of hypotension, hypoxemia, or even cardiac arrest is very important. The timing of intubation, if required (in the field vs. on arrival), may give valuable clues as to potential secondary hypoxic injury. During this portion of the evaluation, a more detailed systematic neurologic examination is obtained if the patient is conscious and cooperative. If the patient is unconscious or sedated, cranial nerve reflexes (pupils, corneas, gag, and cough) are assessed. The scalp is assessed for signs of bleeding from laceration or abrasion, subgaleal hematoma, projectile wound, or palpable fractures. If an open wound is located, it is noted but is not probed or explored for fear of causing further bleeding and increasing the risk of infection. The patient's mastoid and periorbital areas are assessed for ecchymosis indicating basilar skull fracture (mastoid—Battle's sign; periorbital—raccoon eyes). The nose is assessed for signs of CSF rhinorrhea, and, if noted, the trauma surgeon or emergency room physician is instructed (a) to be careful with any subsequent bag-mask pressure ventilation for fear of introducing intracranial air and raising ICP because of ball-valve cranial air entry and (b) not to insert a nasogastric tube if stomach decompression is required, but to decompress the stomach using an orogastric tube (danger of intracranial penetration by way of an anterior basal skull fracture). The ear canals are examined bilaterally for otorrhea, and the tympanic membranes are assessed for hemotympanum. If the patient is unconscious, has no signs of otorrhea, otorrhagia, or hemotympanum, and if sufficient time is available, caloric testing as an additional brain stem reflex test can be done. Given the risk of cervical spine injury in a patient with an acute head injury, oculocephalic reflex testing is usually deferred until cervical spine

injury is excluded.

An unconscious patient should be assessed for a history of loss of consciousness, as well as anterograde or retrograde amnesia, which correlates with the degree and risk of concussion. Any patient with a history of head injury and a GCS score <13 should probably be assessed by CT scan if it is readily available. Patients with a GCS score of 13 to 15 can be assessed with CT scan or observed for at least 23 hours (the time a patient can be held in the emergency department before that patient must be admitted to the hospital). Observation consists of repeated neurologic examinations every 2 hours, with a CT scan obtained rapidly if the patient worsens clinically. A patient with a history of a head injury, a GCS score of 15, and a normal neurologic examination with a normal CT scan of the head can probably be discharged home so long as the patient is returning to a stable social situation with an identified responsible adult who has been instructed in how to monitor and assess the patient for the next 23 hours. The patient should return to the hospital if there is hemiparesis, pupillary inequality, increase in headache, sleepiness, reduction in consciousness, or persistent vomiting.

Intracranial Pressure Monitoring and Control

In general, monitoring of ICP is indicated for patients with a GCS score of 8 or less. ICP monitors usually take the form of either a ventriculostomy or an intraparenchymal fiberoptic pressure probe. A ventriculostomy consists of a percutaneous Silastic tube inserted through a burr hole in the skull that courses through the brain tissue to the lateral ventricle. The tube provides a continuous column of fluid from the ventricular CSF to an external drainage system and can be transduced like an arterial line. A ventriculostomy is the preferred means of ICP monitoring because it is therapeutic at the same time that it provides the necessary ICP data. Given the conditions of the Monroe-Kellie hypothesis, outlined previously, nothing reduces ICP faster or more effectively than actual CSF drainage. Unfortunately, some ventricular systems are too small to safely intubate, and ventricular chambers can collapse to the point where the ventriculostomy no longer effectively transduces pressure. There are also borderline situations in which the need for ICP monitoring is equivocal or uncertain. In these situations, an intraparenchymal fiberoptic ICP monitor is another option. It provides accurate readings of ICP. However, it cannot drain CSF and becomes increasingly less accurate over time because of zero baseline “drift,” which can gradually lead to inaccuracies of approximately 5 mm Hg over the course of 5 to 10 days. With the ICP known and tracked, the actual CPP for the patient can be determined at any given time ($CPP = MAP - ICP$) and adjustments made to maintain it on a running basis.

Acute or persistent elevations of ICP are treated as described in Table 30-3. Once CT scanning has ruled out the presence of an acutely reversible surgical mass lesion, and other measures have had a chance to take effect, hyperventilation to even moderate degrees is avoided whenever possible, to prevent secondary ischemic CNS injury. The mainstay of ICP management in the acute head injury situation is CSF drainage through a ventriculostomy. In the presence of reduced brain compliance, even intermittent removal of volumes as small as 1 to 2 mL can have a dramatic and sustained ICP reduction effect. Mannitol is given in intermittent intravenous boluses of 0.125 to 0.25 g/kg (usually 12.5 to 25 g at a time) every 4 to 6 hours as needed, taking care to follow serum osmolality closely (not allowing it to rise above 315 mOsm/L). The ICP-reducing effects of mannitol can be accentuated by premedication with small intravenous doses of furosemide (10 to 20 mg/bolus) given 5 to 10 minutes before the mannitol dose. Intravenous infusion sedation with an agent that is

short-acting and that can be quickly stopped to allow for neurologic examination (e.g., fentanyl or propofol) will reduce the incidence of struggling against the ventilator, endotracheal tube, or other Valsalva maneuvers, and thus help keep ICP down. Both intravenous sedation and pharmacologic paralysis will reduce muscular tone, thereby increasing venous return from the head and decreasing CO₂ production from muscle contractions, all of which will help with ICP control. Physiologic levels (up to 5 mm Hg) of positive end-expiratory pressure (PEEP) are not likely to have major negative effects on cerebral venous return and ICP, but higher levels of PEEP should be avoided when possible. Serum sodium needs to be carefully monitored because syndrome of inappropriate antidiuretic hormone secretion (SIADH) and resulting hyponatremia can accentuate cerebral edema and ICP problems. Maintenance fluids should consist of normal saline solution with consideration given to the judicious use of intravenous 3% NaCl solution if SIADH is confirmed by urine sodium measurement in the presence of low serum sodium (<135 mEq/L) and elevated ICP. When all else fails, induction of barbiturate coma by bolus injection, followed by continuous infusion, is sometimes necessary. When utilized, the minimum infusion necessary to maintain electrical activity burst-suppression should be confirmed by electroencephalogram (EEG). Induction of barbiturate coma must be considered carefully because it tends to lead to hypothermia, systemic hypotension due to cardiac suppression (which fights against CPP maintenance efforts), and impaired pulmonary ciliary function, which makes patients susceptible to pneumonia. It can also take some time to wear off.

TABLE 30-3 Medical Treatment of Increased Intracranial Pressure

Method	Treatment
Osmotic diuretics	Mannitol 20%, 1 g/kg IV single dose or 0.25 g/kg every 8 hr as needed for repeated usage
Renal diuretics	Furosemide 1 mg/kg IV single dose or 0.25–0.5 mg/kg every 8 hr or more as needed
Maintain normovolemia ^a	IV infusion of crystalloid
Hyperventilation	PCO ₂ 30–35 mm Hg
Elevation of the head	30° elevation

^aSome protocols favor normovolemia or even hypervolemia and hypertension rather than dehydration and normotension. IV, intravenous.

Cerebral Perfusion Pressure

In general, under normal autoregulatory conditions, CBF is not impaired with normal ICP down to MAP as low as 40 mm Hg (CPP ~30 to 32 mm Hg). Even within the globally high ICP situation of pseudotumor cerebri (in which ICP is routinely 27 to 34 mm Hg), the brain functions normally with a CPP of approximately 36 to 43 mm Hg. However, in head injury, cerebral autoregulation has been shown to be dysfunctional and impaired both globally and in the microenvironment at the site of injury, so that CBF can become directly dependent on CPP. Although normal CPP is 50 to 60 mm Hg, in the setting of head injury, a desirable target is a minimum CPP of 60 to 70 mm Hg. CPP is maintained by ensuring adequate cardiac preload (CVP 8 to 10 mm Hg, or pulmonary artery wedge pressure 12 to 15 mm Hg) without volume overload (which could accentuate cerebral edema). Early use of systemic vasopressors is implemented once preload is optimized if a CPP of 60 to 70 mm Hg is not spontaneously achievable. Dopamine has the added

advantage of dilating cerebral surface collateral vessels; however, epinephrine or norepinephrine can also be used and may need to be used if dopamine is insufficient.

Closed Head Injury

Closed head injury (CHI) describes conditions in which the intradural contents of the cranium are not exposed to the outside environment and are not herniating out through a traumatic cranial defect. CSF leak from a basilar skull fracture is one exception that is still considered a CHI. In the civilian sector, and certainly in times of peace, CHI is the dominant form of head injury seen in the U.S. health care system.

Concussion

Concussion is a clinical syndrome of temporary global brain dysfunction that can be inferred from a history of brief loss of consciousness or a period of anterograde or retrograde amnesia surrounding a CHI. A patient with a history suggestive of a concussion and a history of head injury with a GCS score of 13 to 15 is classified as having a minor CHI. Very few of these patients, if imaged, will be found to have a pathologic lesion on CT scan, and the vast majority of these will be nonsurgical in consequence. A concussion does, however, imply significant force transmission to, and absorption by, the brain. Given the delicacy of the CNS, it is not surprising that many of these patients will continue to have annoying symptoms for weeks to months (occasionally for up to 6 to 12 months after injury) until they finally resolve. The condition is known as postconcussive syndrome. To prevent unwarranted anxiety in patients and assist them in coping with it, counseling should be offered regarding the likelihood of syndrome symptoms. These symptoms include persistent recurring headaches, difficulty concentrating, reduced attention span, short-term memory and learning dysfunction, disturbance in normal wake-sleep rhythms, social disinhibition, emotional lability, depression, and social withdrawal. These symptoms tend to be self-limited and usually resolve given sufficient time.

Closed Skull Fractures

Skull fractures can occur in the skull base or the cranial vault. Skull-base fractures involving the anterior cranial fossa may manifest with unilateral or bilateral periorbital swelling and ecchymosis (raccoon eyes). If they involve the orbit roof, floor, and walls, vision acuity and EOMs should be carefully checked to rule out extraocular muscle entrapment by the bone fragments. Involvement of the posterior wall of the frontal sinus, cribriform plate, or planum sphenoidale could indicate risk of early or delayed anterior CSF leak. Anterior cranial fossa skull-base fracture is a relative contraindication for positive pressure bag-mask ventilation and for nasogastric tube placement. The potential risks are intracranial air introduction, elevation in ICP if introduced air cannot subsequently escape (ball-valve mechanism), and intracranial passage of the gastric tube. Basal skull fractures involving the middle cranial fossa are at risk for damaging the ICA in its parasellar/cavernous sinus location. Fractures that extend through the petrous carotid canal exit into the cavernous sinus, or lateral sphenoid sinus wall fractures with sphenoid sinus air-fluid levels may warrant further investigation with CT angiography, MR angiography, or conventional cerebral angiogram. Fractures of the temporal bone can lead to CSF leak through the tympanic membrane (otorrhea) or down the back of the throat via the middle ear and eustachian tube. Visualization of fluid within the mastoid air cells on CT scan should lead to careful search for a temporal bone fracture. Horizontal temporal bone fractures run parallel to the course of the

internal auditory canal. Although they can cause CSF leak, they rarely cause cranial nerve dysfunction. Transverse temporal bone fractures run perpendicular to the course of the internal auditory canal. They imply a much larger transmission of force to the skull base and are much more likely than horizontal fractures to be associated with facial, vestibular, and cochlear nerve dysfunction. They are also occasionally associated with mechanical disruption of the middle ear ossicles. Every patient with a temporal bone fracture should be carefully evaluated for facial nerve function, nystagmus, and hearing loss, as well as CSF leak. Fractures that extend through the petrous carotid canal of the temporal bone may warrant further investigation to rule out ICA injury with CT angiography, MR angiography, or conventional cerebral angiogram (see Chapter 27).

Cranial vault fractures can be linear or comminuted (several fragments). They can be diastatic (gap between the fracture edges) or even depressed. Closed cranial vault fractures require surgical exploration only if they are depressed and the depression is greater than the cross-sectional width of the skull (unlikely to heal cosmetically through remodeling alone), if they occur in a cosmetically obvious area (e.g., forehead), if they are associated with an underlying mass lesion that needs to be excised, or are associated with an area of intracranial air suggesting dural penetration. Diastatic fractures in very young children can lead to a special situation called a “growing skull fracture”. In this situation, dura gets trapped between the edges of the skull fracture and begins to act as a new skull growth plate, preventing proper healing and promoting further diastasis. Growing skull fractures are detected with a 4- to 6-week follow-up skull x-ray and require surgical exploration.

Subdural Hematomas

Subdural hematomas can be acute, subacute, or chronic. Acute subdural hematomas can be spontaneous or traumatic. Subdural hematomas occur between the arachnoid of the brain and the dura of the meninges (Figure 30-5). They are hyperdense on CT scans (white) because of the presence of fresh blood. On CT scan, they appear to follow the curve of the hemispheric surface like the rind of a watermelon. Spontaneous subdurals usually occur because of tearing of a parasagittal bridging vein caused by shearing forces associated with even minor CHIs or cerebral acceleration–deceleration. They are more common in elderly patients who have an accentuated distance between their brain and dura because of cerebral atrophy. They are also more common in patients taking anticoagulant medications (e.g., warfarin, aspirin, dipyridamole, clopidogrel bisulfate). Posttraumatic subdural hematomas are usually associated with an underlying cortical brain injury (e.g., cortical laceration or contusion). As a result, they can be either venous, arterial, or mixed in origin. They carry a significantly worse prognosis than their spontaneous counterparts. Not all subdural hematomas require surgical evacuation. If they are small enough (e.g., <30 mL volume) and the patient is doing well clinically, the patient can be treated conservatively with careful follow-up, neurologic examination, and serial CT scanning. The majority of subdural hematomas will naturally resorb.

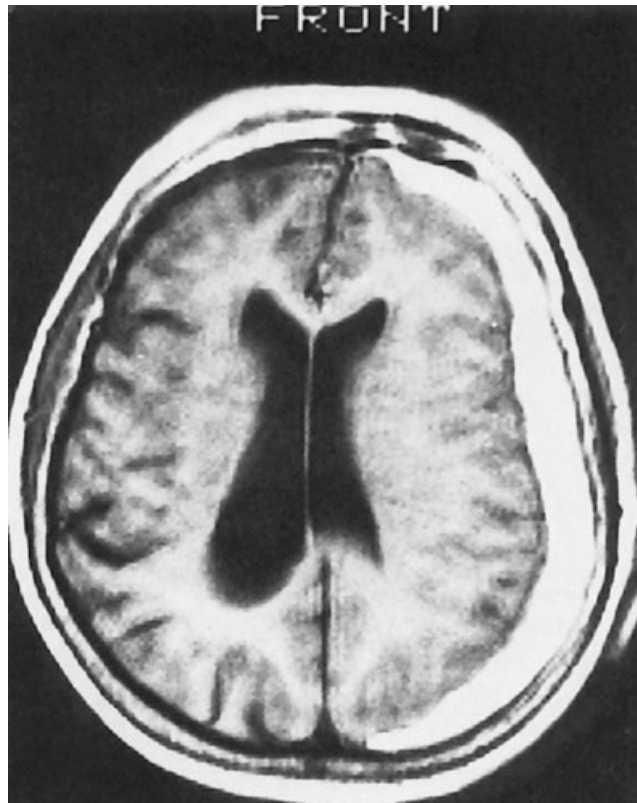

Figure 30-5 Magnetic resonance imaging of a subacute subdural hematoma. (From Lawrence PF. *Essentials of Surgical Specialties*. 3rd ed. Philadelphia, PA: Lippincott Williams & Wilkins; 2007.)

Within 7 to 14 days the RBCs in the clot begin to lyse and the hematoma may appear as a mixed density mass or even isodense compared with brain. At this subacute stage, the hematoma can sometimes be difficult to see on CT scan, but its presence can usually be detected with careful image windowing, inferred from unilateral loss of gyral surface pattern, or inferred by mass effect on the ipsilateral lateral ventricular. If the hematoma has not been absorbed by approximately 4 to 6 weeks after formation, the body will have walled it off by forming an enclosing membrane of fragile neovascularity, which can easily rebleed with minor trauma. The clot itself is fully lysed, is liquid in consistency (either straw-colored fluid or crank-case-oil appearance grossly, depending on age), and can usually be effectively drained through one or two burr holes.

Epidural Hematomas

Epidural hematomas are acute in origin. They occur between the skull and the dura (Figure 30-6). They are usually associated with adjacent skull fractures. On CT scan they tend to appear biconvex (lenticular) in shape because they can extend only to the next point of dura attachment to the cranial vault (usually a suture line, i.e., coronal or squamosal suture). In adults, fractures of the temporal squama are worrisome because they can be associated with epidural hematomas from damage to the MMA. Given the size of the artery involved and the direct lateral vector the associated clot places on the supratentorial temporal lobe, they are at great risk for rapid enlargement (even in a delayed fashion in a normal-appearing patient) and early herniation syndrome. Fractures in other locations and fractures in the vascular calvarium of children more commonly lead to venous epidural hematomas. Not all epidural hematomas require surgical evacuation. If they are small enough (e.g., <30 mL volume), the patient is doing well clinically. If the location and skull fracture do not suggest MMA

involvement, they can be followed conservatively with careful neurologic examination and serial CT scanning. The majority will go on to naturally resorb. Given the fact that the dura remains intact as a protective layer and the fact that they are not routinely associated with underlying direct brain, epidural hematomas carry a much better prognosis than subdural hematomas of the same size and location.

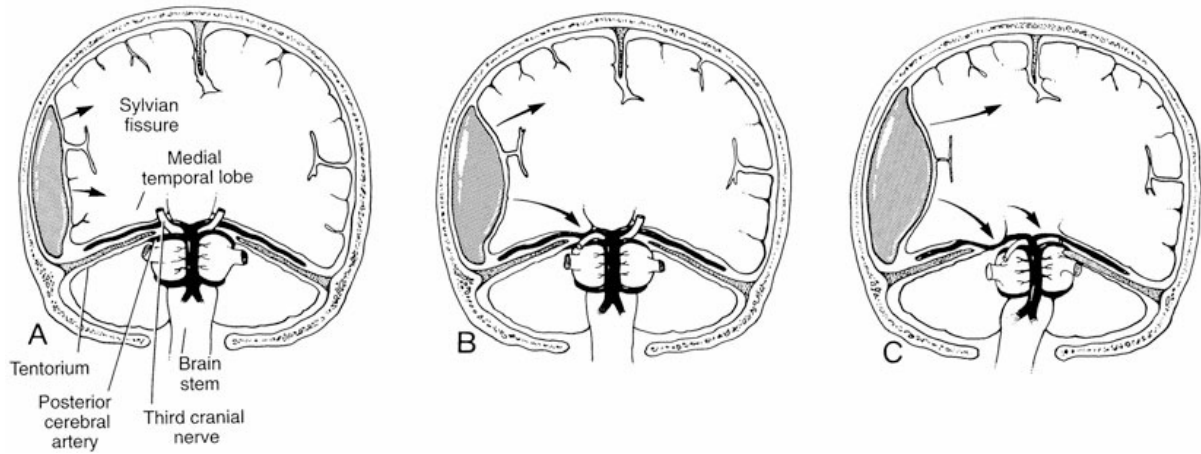

Figure 30-6 A, Extracerebral clot with local brain compression. B, Early transtentorial herniation. C, Late stage of herniation. (From Lawrence PF. *Essentials of Surgical Specialties*. 3rd ed. Philadelphia, PA: Lippincott Williams & Wilkins; 2007.)

Contusions and Intraparenchymal Hematomas

Cerebral contusions are literally tissue bruises of the brain. Following acceleration–deceleration forces, they tend to occur on the inferior surface of the brain (inferior frontal lobes and inferior temporal lobes) because of abrasion of the brain against the irregular anterior cranial fossa and middle cranial fossa bony floor. The rapid acceleration–deceleration forces lead to translational brain movements within the CSF-filled cranial cavity. The forces also tend to act on the anterior poles of the brain (frontal pole, temporal pole, and occipital pole), because these surfaces impact against the inner surface of the cranium during the same translational brain movements. With direct blows to the head, they can occur directly underneath the point of impact (coup injury) as a result of overlying skull fracture or transmission of percussive force. Coup injuries are often associated with contrecoup injuries involving the brain on the opposite side of the head. Injury occurs when that opposite area is suddenly translated against the inner skull surface as a result of translational brain movement or a fall to that side, leading to a second cranial impact on the opposite side. If the contusion is associated with disruption of a moderately large tissue blood vessel, a frank intraparenchymal hematoma can develop. Contusions can also lead to brain tissue homogenization and are thus at risk for causing coagulopathy from tissue thromboplastin release, which can lead to conversion of a contusion into a hematoma or enlargement of the contusion. Most contusions can be managed conservatively without operation, and smaller traumatic hematomas can also be managed conservatively so long as the patient does not have a coagulopathy and is doing well clinically. Most contusions and intraparenchymal hematomas warrant a follow-up CT scan 12 to 24 hours later to rule out lesion evolution or enlargement.

Penetrating Head Injury

Penetrating head injury includes open skull fractures and projectile injuries. They are much more common in

military conflicts than in peacetime and more common in urban than in suburban or rural civilian settings.

Open Skull Fractures

Open skull fractures require operative exploration if they are associated with brain herniation, significant underlying hematoma or other surgical mass lesion, CSF leak, localized intracranial air on CT scan, or fragments of bone driven into the brain or if they are significantly depressed. The goal in these explorations is to restore dural integrity, debride intraparenchymal foreign bodies, deal with any associated brain injury or intracranial hematoma, and repair depressed or comminuted skull fractures. Simpler open skull fractures can be treated with local irrigation, antibiotics, and scalp closure in layers in the emergency department.

Cerebral Gunshot Wounds and Other Projectile Injuries

Cerebral gunshot wounds (GSWs) can be very serious injuries. Indicators of a very poor outcome even with surgical intervention include a GCS score of 8 or less, as well as bihemispheric involvement, transventricular passage, multilobar dominant hemisphere involvement, and brain stem involvement. These injuries often involve tremendous energy transmission to the brain, often associated with extensive cavitation and homogenation of brain tissue. They are also associated with a high incidence of disseminated intravascular coagulation and coagulopathy. The decision whether to explore surgically is based on the patient's age, neurologic status, and the extent of anatomic damage. Goals of surgery include obtaining hemostasis, debriding obviously dead brain and hematomas, removing superficial and readily accessible bone fragments, and restoring dural integrity. Deeper explorations in an attempt to retrieve additional bone fragments or the bullet itself will not reduce the incidence of subsequent infection or posttraumatic seizures, may cause further brain damage, and are no longer generally recommended. The patient is treated with intravenous antibiotics and anticonvulsants.

A GSW is caused by high-velocity projectiles with tremendous force transmission ($E = MV^2$). Shrapnel fragments or other foreign body projectiles may or may not have a larger mass than a bullet, but they are usually not traveling at as great a velocity. As a result, the prognosis for patients injured with these projectiles is generally better than those with cerebral GSWs, and the surgical outcomes are usually better as well. The surgical principles and goals remain the same.

Traumatic Cerebrospinal Fluid Leak

Traumatic CSF leaks associated with open cranial injuries usually require surgical exploration for debridement and dural closure. CSF leaks associated with basilar skull fractures are another matter. These patients are kept on bed rest with their head elevated to 30° to 45°. Most of these CSF leaks will spontaneously cease and heal within 3 to 5 days. If they do not, a trial of lumbar drainage may allow the major subset of the remainder to go on to heal without surgery. Prophylactic antibiotics to prevent meningitis have not been shown to be effective and may select for resistant organisms. If the patient develops a fever, an LP is performed if safe according to associated injuries, and antibiotics started only after the CSF culture has been sent to the laboratory. Broad-spectrum antibiotics are tailored by organism identification and antibiotic sensitivities once they are known. Only those who fail conservative management acutely or because of delayed recurrent CSF leak require surgery to repair the defect. Goals of surgery include restoration of dural integrity with dural patch grafting and treatment of any predisposing hydrocephalus that may be present. Skull-base surgical techniques

including vascularized, pedicled, pericranial grafts (for anterior cranial fossa leaks), endoscopic or microscopic trans-sphenoidal approaches (for sphenoid sinus leaks), or transmastoid temporal bone approaches (for temporal bone origin leaks) are often the most effective. Preoperative precise definition of the probable leak site by CT cisternography can be most helpful.

Scalp Lacerations

The scalp is very vascular, and scalp lacerations can lead to significant blood loss, particularly in children. All scalp blood vessels lie between the galea and the dermis. As a result, scalp bleeding can be easily controlled by placing the galea under tension by grasping it with a hemostat or a suture. Scalp lacerations require generous irrigation, occasional debridement, and careful closure. The scalp may be closed in a single layer. However, placing a few interrupted absorbable stitches to reapproximate the galea before closing the skin controls scalp bleeding, takes the tension off the epithelial closure, and leads to a more cosmetically acceptable scar.

Brain Attack and Cerebrovascular Disease

“Stroke” is a term that reflects a sudden ictus (being struck down). Strokes are sudden cerebrovascular events that can be classified as ischemic infarction or intracerebral hemorrhage (ICH). ICH can be further divided into spontaneous IPH and SAH. Ischemic infarction is the most severe and permanent form of symptomatic atherosclerotic cerebrovascular disease that also includes transient ischemic attacks (TIAs—reversible ischemic neurologic deficit lasting <24 hours) and reversible ischemic neurologic deficits (transient focal neurologic deficits that last >1 day but <1 week). Risk factors for cerebral atherosclerotic disease include family history, hypertension, smoking, diabetes mellitus, and hyperlipidemia. Risk factors for IPH include hypertension, drug use (especially cocaine and methamphetamine), dementia, and coagulopathy. Risk factors for aneurysmal SAH include family history and a prior history of a berry aneurysm.

Transient Ischemic Attacks

TIAs often precede the onset of permanent ischemic stroke, and they can serve as a warning sign to allow intervention to prevent a stroke. Seventy percent of TIAs last <10 minutes. Common symptoms include transient monocular visual obscuration (amaurosis fugax), unilateral motor weakness, unilateral sensory paresthesias or numbness, or speech deficit. Most TIAs result from either artery-to-artery emboli or cardiac origin emboli. The most common source of artery-to-artery emboli is an atherosclerotic plaque at the carotid bifurcation. The MCA distribution is the one most commonly affected by both TIAs and ischemic infarctions. Patients with TIAs should be assessed for carotid bruits (2% per year stroke risk with a symptomatic carotid bruit, 0.1% to 0.4% annual stroke risk for an asymptomatic carotid bruit). Their STA pulses should be assessed for asymmetry (increased STA pulse may indicate near occlusion of the ipsilateral ICA). Funduscopic examination should be done to assess for cholesterol plaques and central retinal artery occlusion. They should also be assessed for treatable cerebral atherosclerotic risk factors. In general, the risk of cerebral ischemic infarction after a TIA is approximately 5% per year. Rapid repetitive or clustering of TIAs (crescendo TIAs) is a particularly risky and ominous situation that should lead to aggressive search for a treatable source with consideration given to anticoagulation with heparin until the workup can be completed. Initial workup for cause should include cervical carotid imaging (carotid duplex ultrasonography, MR

angiography, CT angiography, or cerebral angiography), 12-lead electrocardiogram, 24-hour Holter monitoring, and echocardiography (transesophageal is superior to transthoracic). A vascular coagulopathy panel, lipid screening panel, and basic screening studies to assess for arteritis should be considered.

Ischemic Infarction

Ischemic infarction can occur from a loss of CBF caused by cervical ICA or VA occlusion or cerebral embolus. Embolic infarction is overwhelmingly more common and can occur from artery-to-artery emboli (carotid bifurcation is the most common source), a primary cardiac source (due to atrial fibrillation, postmyocardial infarction mural thrombus, or cardiac valvular disease), or transmission of a venous emboli resulting from deep venous thrombosis through a patent foramen ovale. Small, flow-related strokes can occur from progressive hypertension-related arteriolar sclerosis affecting the small perforating end arteries of the diencephalon (basal ganglia, thalamus, and internal capsule), brain stem, and deep cerebellar nuclei. These lacunar strokes can be either silent or surprisingly symptomatic, given their small size relative to the eloquence and redundancy of function of the deep cerebral areas affected. Unlike ICH patients, who usually present with sudden-onset headache with or without alteration of consciousness, nausea, or vomiting, patients with ischemic infarction usually present with a rapid onset of neurologic deficit, with little or no headache and only rarely effects on the level of consciousness. CT scan may appear normal and is primarily obtained to rule out ICH or hemorrhagic conversion of an ischemic infarction, but MRI will show a diffusion defect in the area of intracellular cytotoxic edema. Medical workup is similar to that described for TIAs.

If the patient has an appropriate neurologic assessment, does not show blood on the CT scan, and presents for initiation of therapy within 3 hours of ictus, intravenous tissue plasminogen activator (tPA) has been shown in prospective randomized clinical trials to improve patient neurologic outcome with a finite but acceptable risk of ICH. For selective endovascular delivery of thrombolytics, this 3-hour therapeutic window can be extended to 6 hours for ICA distribution emboli or thrombosis and to 12 to 24 hours for posterior circulation vertebrobasilar disease.

A completed ischemic infarction contains a central area of irreversibly dead brain surrounded by an ischemic penumbra region of brain with persisting marginal CBF. This ischemic penumbra region is susceptible to secondary ischemic injury with subsequent stroke enlargement if blood flow is not maintained to this region. Thus, overly strict blood pressure control is generally unwise in the setting of ischemic infarction, particularly for a patient whose brain is used to basal levels of hypertension. Generally, as long as coagulopathy is not present, and the spontaneous pressure levels are not malignant (roughly ≥ 200 mm Hg systolic), blood pressure should be allowed to seek its own desired level and hypotension should be avoided and treated.

The early mortality rate from completed and irreversible ischemic infarction is generally $<20\%$, but can be as high as 33% for complete MCA distribution infarctions and as high as 50% for complete ICA distribution (ACA + MCA) infarctions. Death in these large strokes is usually from progressive edema, mass effect, elevated ICP, and herniation syndrome. Maximal edema and risk of death generally peaks 3 to 5 days after the initial event. Decompressive craniectomy can be a lifesaving measure in these situations. All the previously mentioned methods of dealing with elevated ICP are employed.

Intraparenchymal Hemorrhage

IPH can result from hypertensive arteriolar disease, amyloid angiopathy, drug abuse, coagulopathy, AVM rupture, hemorrhage into a brain tumor, cerebral infection, or vasculitis. Hypertension, amyloid angiopathy, and drug abuse (especially cocaine and methamphetamine) are currently the most common causes. IPH usually presents with symptoms of headache, with nausea or vomiting associated with a sudden new neurologic deficit. Level of consciousness is much more likely to be affected in these patients than in patients with ischemic infarctions. The mortality rate for IPH is much higher than that for ischemic infarction and currently exceeds 50%, despite aggressive efforts at intervention.

Hypertensive Hemorrhage

Hypertensive hemorrhage typically occurs in patients with a prior history of hypertension. Patients usually have systolic blood pressures of 190 mm Hg or higher (often ≥ 200 mm Hg systolic). Common locations for hypertensive hemorrhage parallel the locations for lacunar infarctions and include, in decreasing order of frequency, the basal ganglia (putamen most common), thalamus, brain stem, deep cerebellar nuclei, and deep hemispheric white matter. Multiple prospective randomized clinical trials, including the recent surgical treatment for ICH trial, have shown that the neurologic damage is done by the tissue trauma caused by the initial hemorrhage, and that routine surgical primary clot evacuation does not improve neurologic outcome or survival. Generally, most neurosurgeons currently reserve primary clot surgical evacuation for three special circumstances: (a) when the clot is in the cerebellum and is large enough to cause direct brain stem compression, as well as obstructive hydrocephalus; (b) when the patient has a normal level of consciousness, deteriorates while an inpatient, and can be in the operating room with surgery initiated in less than an hour; and (c) younger, healthier patients with good neurologic function who present with clots 300 mL or greater in volume. Short of primary clot evacuation, surgical insertion of a ventriculostomy is often indicated to relieve or prevent obstructive hydrocephalus in cases of smaller cerebellar clots and cases of IPH with intraventricular extension and to serve as an ICP monitor to guide best medical therapy. Unlike in ischemic infarctions, there is no significant at-risk ischemic penumbra area surrounding the IPH. The major risk is of clot enlargement through rebleeding. Thus, careful blood pressure control with titrated intravenous infusions and strict control of coagulopathy are critical steps. Encouraging preliminary results are also being reported for using concentrated recombinant factor VII as a means of preventing clot enlargement over the first 24 to 48 hours after presentation.

Amyloid Angiopathy

Amyloid angiopathy is a vasculopathy characterized by fragile cerebral arteries resulting from amyloid protein deposition in the vessel wall, which appears as apple-green birefringence with polarized light under the microscope. It predominantly occurs in the elderly and is positively associated with Alzheimer's disease. Indeed, at least 50% of patients with amyloid angiopathy IPH have a prior history of symptomatic dementia. Amyloid hemorrhages tend to be subcortical and lobar in location. The parietal lobe at the parietal-occipital junction is most common followed by the frontal lobe. The hemorrhages can be quite large, but are often remarkably well tolerated because of preexisting cerebral atrophy. Surgical intervention is generally reserved for clots 30 mL or greater in patients with good neurologic condition. The best functional outcomes are achieved in patients who have clots in the nondominant hemisphere but who do not have any baseline dementia. Given the underlying vasculopathy present throughout the brain, it should not be surprising that

amyloid hemorrhage resection cavities carry a much higher recurrent hemorrhage risk than other surgical resection (SR) cavities.

Arteriovenous Malformations

AVMs are usually congenital. They consist of multiple arteriovenous communications that form a knot of feeding arteries and draining veins within brain tissue (Figure 30-7). Because of the abnormal structure of the vessel walls and the direct communication between the feeding and draining vessels, clinical signs of rupture are common. The second most common presenting symptom is seizure. Bleeding is typically intraparenchymal rather than subarachnoid and is approximately 2% to 3% per year for typical AVMs. Hemorrhage usually occurs from the thinner-walled venous portion of the malformation that still contains arterial pressure blood. AVMs with accentuated risks of hemorrhage include those with venous outflow obstruction and those with associated feeding artery aneurysms. Potentially curative treatment includes tightly focused and stereotactically delivered, single high-dose radiation (**stereotactic** radiosurgery), or microsurgical excision, and, rarely, endovascular embolization. Surgical morbidity and mortality for AVMs is related to the size of the lesion, the eloquence of the brain involved, and the presence or absence of deep venous drainage to the vascular nidus. Stereotactic surgery (SR) leads to myointimal cell proliferation on the vascular channel walls, eventually leading to complete nidus occlusion in approximately 75% to 80% of cases over a period of 3 years. Endovascular embolization of AVMs is only rarely curative. It can, however, serve a temporizing protective role against initial rehemorrhage, as well as assist in optimizing the safety and efficacy of subsequent SR or microsurgical excision.

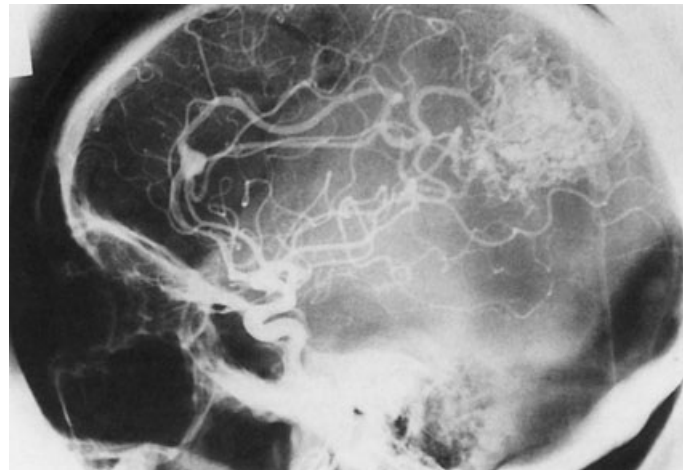

Figure 30-7 Lateral angiogram of a parietal arteriovenous malformation. An aneurysm is located proximally on an enlarged feeding vessel. (From Lawrence PF. *Essentials of Surgical Specialties*. 3rd ed. Philadelphia, PA: Lippincott Williams & Wilkins; 2007.)

Aneurysmal Subarachnoid Hemorrhage

Unruptured berry (saccular) aneurysms tend to occur at vascular bifurcations and tend to project in the direction that the blood would have gone without the bifurcation present. Much rarer forms of cerebral aneurysm include fusiform aneurysms (often atherosclerosis-associated) and infectious aneurysms (mycotic aneurysms). Approximately 5% of people in the U.S. general population are thought to have berry aneurysms

at any given time. They are named after the main branch occurring at their point of origin. Anterior circulation aneurysms are more common (85%) than posterior circulation aneurysms (15%), and, depending on the series reporting, either aCom A or pCom A aneurysms are most common (Figure 30-8). Aneurysms are multiple in 20% of cases, with bilateral mirror aneurysms most commonly affecting the MCA, followed by the intracavernous ICA. The tendency for aneurysms can run in families, particularly for patients with multiple aneurysms. The annual rate of rupture for berry aneurysms >9 mm diameter is estimated to be 2% to 3% per year, but is estimated to be 1% or less per year for aneurysms less than 1 cm in diameter.

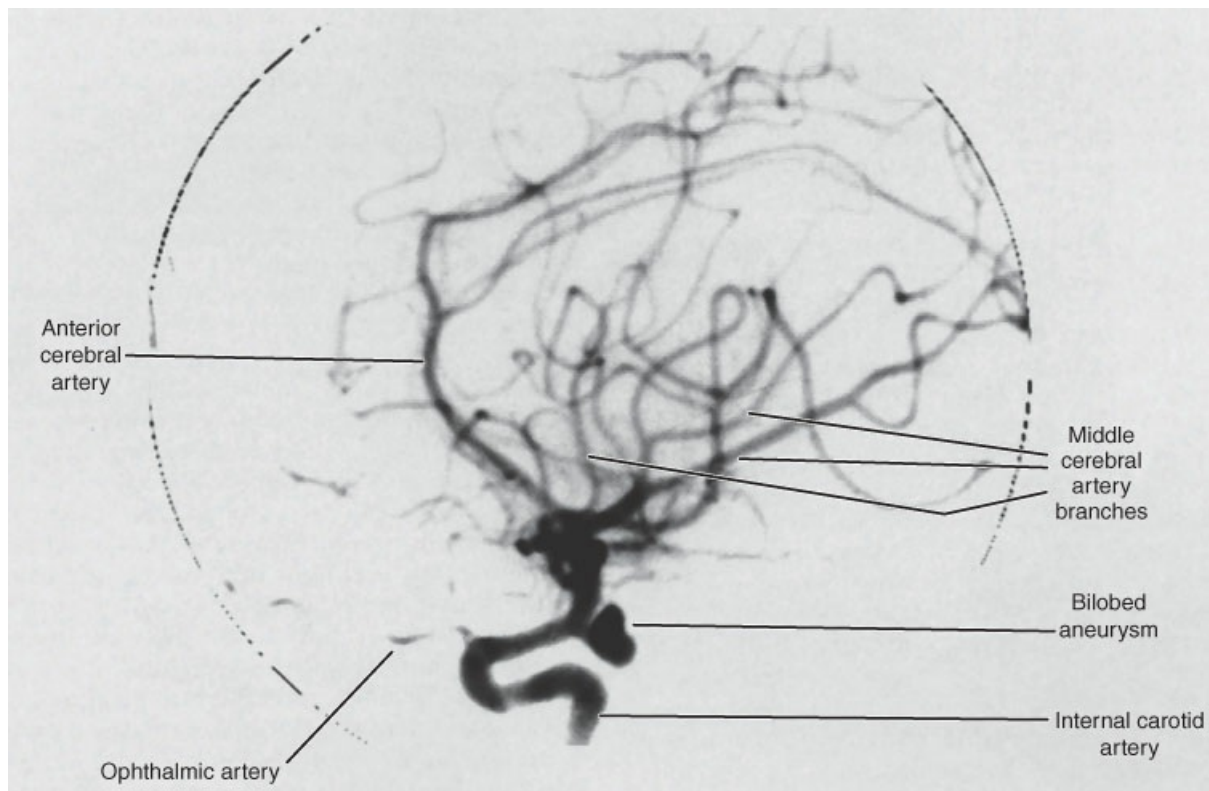

Figure 30-8 Internal carotid artery with an aneurysm in the posterior communicating artery. (From Lawrence PF. *Essentials of Surgical Specialties*. 3rd ed. Philadelphia, PA: Lippincott Williams & Wilkins; 2007.)

Aneurysmal SAH is characterized by a sudden onset of severe headache often associated with immediate loss of consciousness. In those with milder forms who do not lose consciousness, nausea, vomiting, stiff neck, photophobia, and drowsiness are common symptoms. Approximately 50% will have a history of a probable “sentinel bleed” marked by transient severe headache 1 to 2 weeks before their current SAH. The remaining patients presenting with normal level of consciousness may actually be presenting with their sentinel bleed. Examination may reveal meningismus, and fundoscopic examination may reveal hemorrhages into the subhyaloid membrane. Approximately 35% of patients with aneurysmal SAH die before they reach a hospital or before they can be stabilized. Another 40% will die or remain functionally dependent from neurologic deficit as a result of rebleeding or ischemic vasospasm injury. Only 25% of patients will return to a functionally independent state after aneurysmal SAH. CT scanning is approximately 90% effective in detecting acute SAH, and sensitivity can be increased to approximately 95% to 98% by performing an LP in patients with a highly suggestive history but a negative or equivocal CT scan. CT angiogram can rapidly determine whether a

cerebral aneurysm is present and guide subsequent treatment decisions. SAH is an extremely dangerous condition.

The initial risk of a ruptured aneurysm is the risk of rehemorrhage if the aneurysm is not sealed by either microsurgical clipping or endovascular coiling. Rehemorrhage is statistically maximal in the first 12 to 48 hours after initial hemorrhage. The mortality rate of a rehemorrhage is approximately 50%. The next risk after SAH is ischemic deficit from delayed vasospasm, which tends to begin 3 to 10 days after SAH and usually resolves by 2 weeks after SAH. The third risk is from the development of hydrocephalus from RBCs and subsequent CSF debris interfering with arachnoid villi CSF absorption. Clinical outcome after SAH and the subsequent risk of vasospasm is directly related to the patient's clinical condition on presentation (Hunt and Hess clinical grades 1 to 5) and the degree of blood present in the basal cisterns on CT scan (Fisher grades 0 to 3).

Patients diagnosed with SAH are admitted to the intensive care unit and are given phenytoin to prevent seizures and nimodipine (an oral calcium channel blocker) to help prevent vasospasm. An arterial line to monitor and strictly control blood pressure and a central line to monitor and optimize intravascular volume are usually needed. If hydrocephalus is present, consideration is given to placing a ventriculostomy without allowing rapid ventricular decompression. Until the aneurysm is protected by coiling or clipping, the patient is protected from anxiety, stress, or straining by being placed in a quiet environment and given anxiolytics, stool softeners, and analgesics as needed. If intubated, the patient is premedicated before any endotracheal suctioning.

Initial clinical decision making usually centers on deciding whether to take the patient urgently to surgery or to have an angiogram performed. Angiography provides a better determination of anatomic detail and information as to the technical possibility of endovascular coiling. Because microvascular clipping is known to be both definitive and permanent, patients who are young, with uncomplicated anterior circulation aneurysms, and who are in good clinical condition (Hunt-Hess grades 1 to 3) are more often treated with microsurgical clipping. Patients who are elderly, have significant medical problems, have complex or posterior circulation aneurysms (PICA excepted), and who are in poor clinical condition (Hunt-Hess grades 4 to 5) currently tend to undergo endovascular coiling. In the future, an increasing number of aneurysms are likely to be treated by endovascular means, thus avoiding craniotomy, if the early success rates prove to be durable over the long term.

Once the aneurysm is protected from rerupture, the focus shifts to preventing and detecting vasospasm. Nimodipine is continued while daily transcranial Doppler cerebral artery velocities are monitored for upward trends that would indicate vasoconstriction. Intravascular volume is expanded to optimize cardiac preload and to optimize blood viscosity for small-vessel rheology purposes through hemodilution down to a hematocrit of 30 to 32. If symptomatic vasospasm develops, the patient is treated with vasopressors to elevate systolic blood pressure to 160 mm Hg or greater. Vasospasm is best confirmed by cerebral angiography, which can also allow for endovascular treatment with either chemical (selective intra-arterial papaverine or a calcium channel blocker) or mechanical angioplasty with a soft balloon. Continued CSF drainage at this point can lower ICP and maximize CPP for a given MAP. Ultimately, approximately 20% of surviving patients will require a ventriculoperitoneal CSF shunt for persisting or delayed hydrocephalus. Delayed hydrocephalus usually presents 4 to 8 weeks after SAH and is characterized by a loss of cognitive and consciousness recovery

milestones.

Brain Tumors

Brain tumors are classified as either primary (arising from the brain, cranial nerves, and surrounding meninges) or secondary (metastasizing to the brain from a primary cancer elsewhere). Primary brain tumors can be further characterized by being either primary parenchymal tumors (either neuronal-glial or immune system in origin) or extraparenchymal. Pediatric primary brain tumors are also often considered as a separate category. Symptoms from brain tumors can arise from brain tissue destruction, brain tissue mass effect, or dysfunction resulting from compression by the brain tumor mass or associated vasogenic edema. The latter two causes are potentially reversible with surgical decompression of mass effect and treatment of vasogenic edema with steroids, respectively. Symptoms from brain tumors usually arise either from generalized phenomena such as increased ICP from tumor mass, vasogenic edema, hydrocephalus (e.g., headache, nausea, vomiting, papilledema, diplopia), or seizures (if the lesion is cortical and supratentorial). More specific symptoms relate to the area of the brain involved and commonly include motor weakness, sensory deficits or paresthesias, speech deficits, visual field cuts, ataxia, endocrine dysfunction, or deficits in other higher cortical functions. Seizures occur in 26% of cases of brain tumor, and a new-onset seizure in an adult should be considered to indicate a potential brain tumor until proven otherwise.

MRI is the test of choice for evaluating brain tumors. However, CT scanning and cerebral angiography can provide complementary information regarding the presence of calcium; bone or skull erosion, destruction, or involvement; tumor vascularity; and the relationship of the mass to important cerebral blood vessels. These neuroimages indicate whether the tumor is intrinsic or extrinsic to the brain, show its location, and suggest its histology (Figure 30-9). Stereotactic biopsy is often helpful in establishing the cell type and in confirming the diagnosis (Figure 30-10).





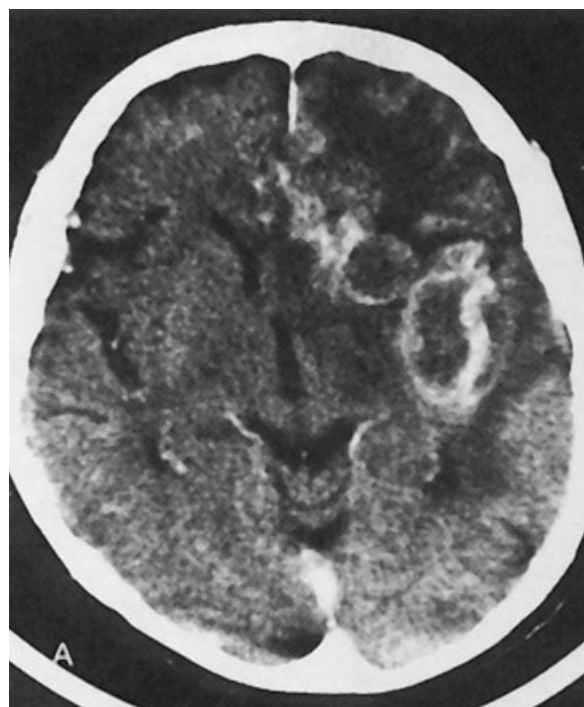

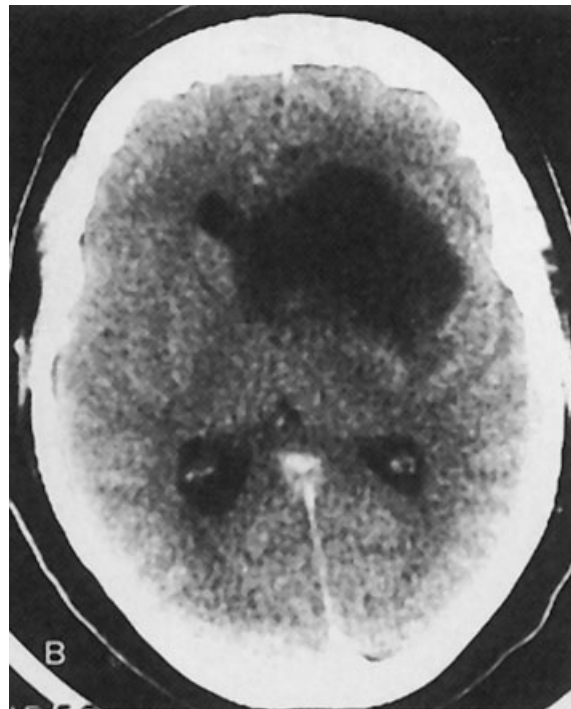

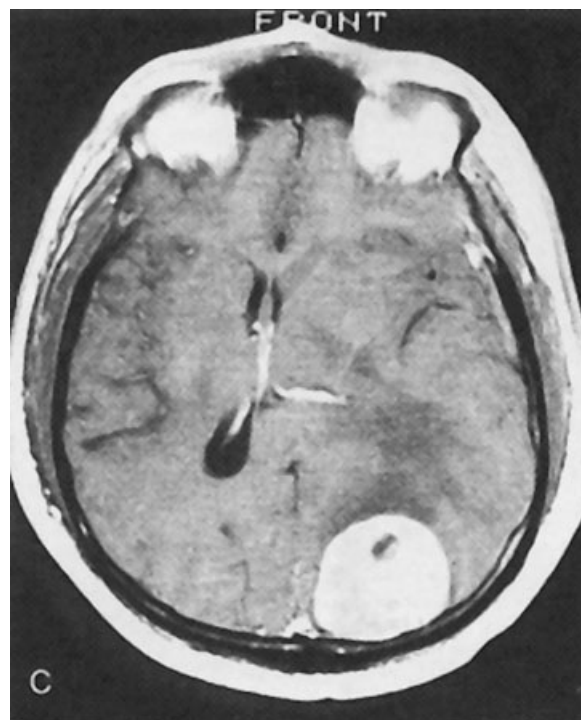

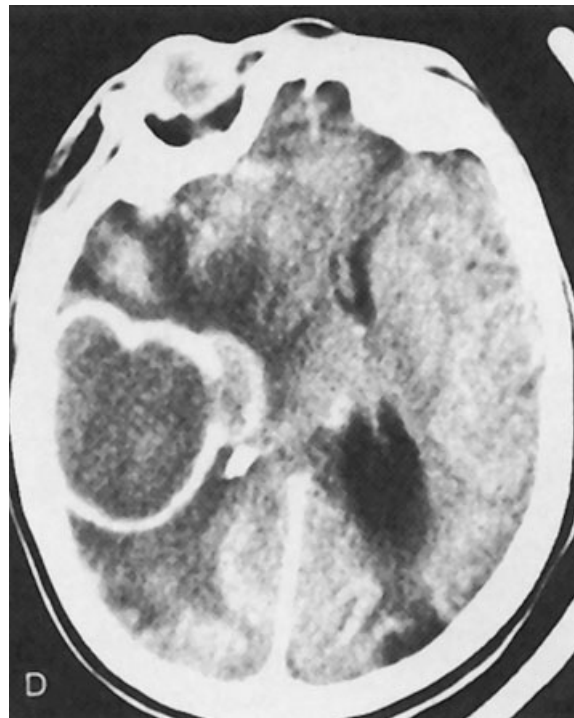

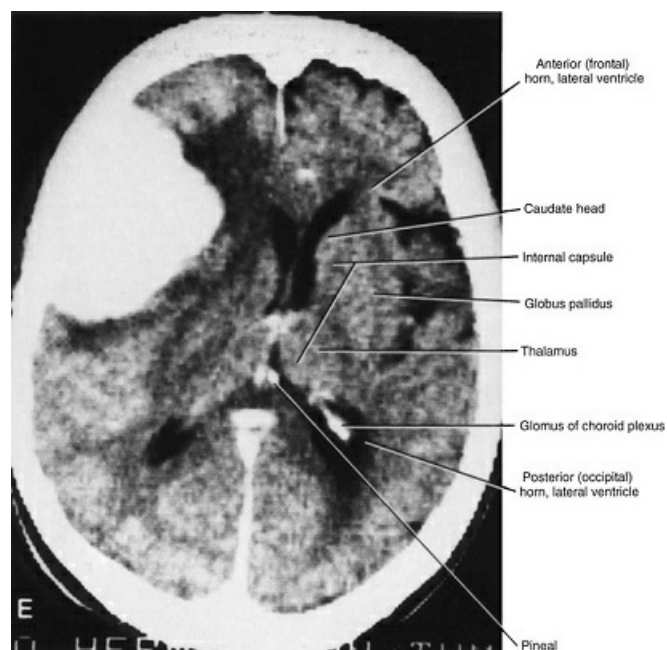

Figure 30-9 Enhanced computed tomography scans showing brain disorders. **A**, Glioblastoma multiforme. **B**, Low-grade astrocytoma. **C**, Metastatic melanoma. **D**, Brain abscess. **E**, Meningioma. (From Lawrence PF. *Essentials of Surgical Specialties*. 3rd ed. Philadelphia, PA: Lippincott Williams & Wilkins; 2007.)

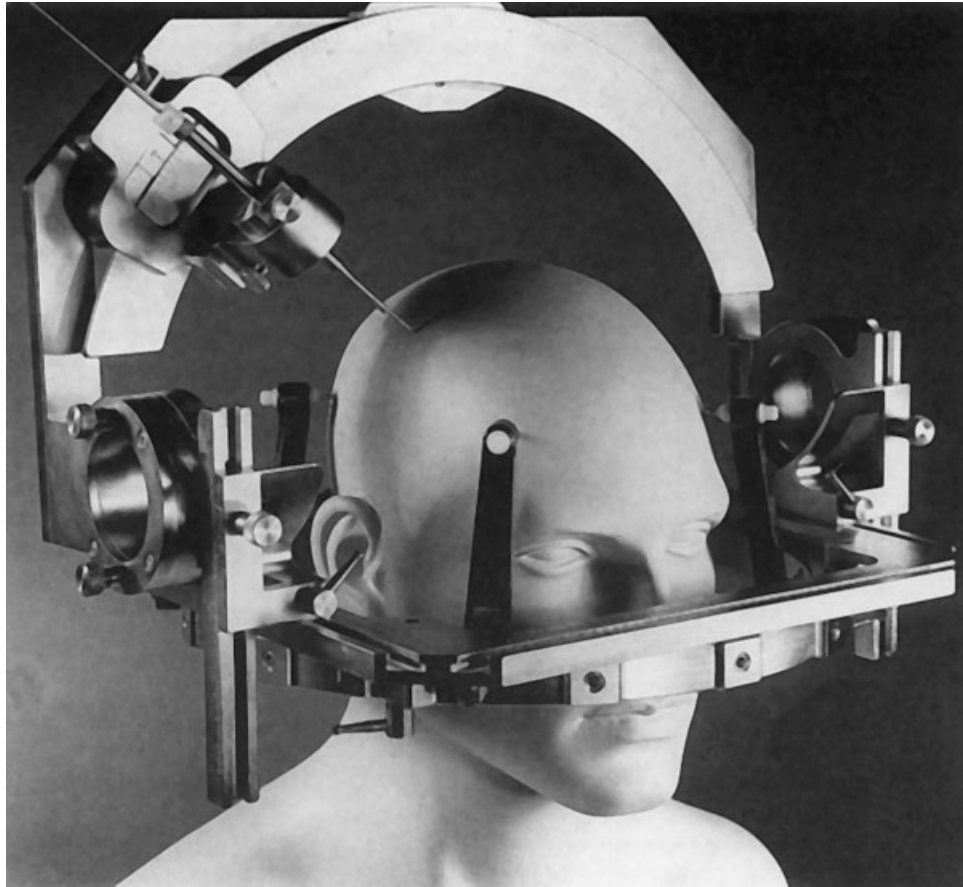

Figure 30-10 Stereotactic biopsy. (From Lawrence PF. *Essentials of Surgical Specialties*. 3rd ed. Philadelphia, PA: Lippincott Williams & Wilkins; 2007.)

Secondary (Metastatic) Brain Tumors

Metastatic brain tumors are 4 times more common than primary brain tumors (see Figure 30-9C). They have an annual incidence of 36/100,000/year. There are more than 100,000 new patients with metastatic brain tumor diagnosed every year in the United States. At the time of clinical diagnosis, approximately 37% to 50% of patients present with a single lesion and 50% to 63% have multiple tumors. Lung cancer is the most common CNS metastasis, closely followed by breast cancer in women. Melanoma is the most common histology to present with multiple lesions, and renal cell is the most likely histology to present with a single lesion. Most patients present with a brain metastasis within 6 months to 2 years of the diagnosis of their original primary tumor. Symptoms of the metastatic brain tumor lead to the initial discovery of cancer in 15% of cases. Approximately 43% to 60% of these patients will have an abnormal chest x-ray film, either from a primary lung tumor or from additional pulmonary metastases. In 1% to 5% of cases, the primary source of the metastasis is not found in initial workup. Melanoma, choriocarcinoma, renal cell carcinoma, and thyroid carcinoma are the most common histologies to present with an intratumoral hemorrhage.

Primary Brain Tumors

Primary brain tumors have an annual incidence of 9.9/100,000/year. Primary parenchymal brain tumors constitute 63.6% of the total and primary extraparenchymal tumors 36.4%. Primary parenchymal tumors are predominantly malignant tumors and include tumors of glial origin (~97%) and primary CNS lymphoma

(PCNSL ~3%). Glial-origin tumors are truly benign in only 18% of cases. The remaining tumors consist of low-grade, intermediate-grade, and high-grade glial malignancies. All PCNSLs are malignant. On the contrary, only approximately 5% of primary extraparenchymal brain tumors are malignant. The majority are benign tumors and include meningiomas (65%), cranial nerve schwannomas (18%), pituitary tumors (16%), and craniopharyngiomas (2%).

Benign brain tumors are often best treated with surgical excision, which can be curative. If they are small enough and have an appropriate relationship to surrounding sensitive structures, many benign tumors can be treated with stereotactic radiosurgery. Fractionated radiotherapy is best avoided for patients with benign tumors and normal life expectancies because of concerns for cognitive side effects. It is often reserved for recurrent tumors or for tumors too large or inauspicious for stereotactic radiosurgery. Malignant brain tumors can be treated with SR or stereotactic radiosurgery to maximize local control. SR also provides histologic diagnosis and relief of symptomatic mass effect. Most malignant brain tumors can also be treated with varying combinations of fractionated radiotherapy and chemotherapy, with varying degrees of success. Long-term survival (>5 years) and cure are unfortunately rare for most malignant brain tumors.

Glial Tumors

Glia are the supporting cells in the CNS, and the overwhelming majority of primary parenchymal brain tumors are gliomas. Astrocytes are the structural scaffolding of the CNS neuropil. They serve as metabolic nurse cells for the neurons and help maintain extracellular ionic, neurotransmitter, and metabolic homeostasis. Oligodendrocytes manufacture myelin and provide electrical insulation for axons. Ependymal cells line the ventricular system. They are important in maintaining CSF barrier and have a role in CSF physiology and homeostasis. Both neurons and glia originally derived from a common multipotential stem cell that went on to differentiate into a glial-restricted precursor cell and a neuronal-restricted precursor cell. Ependymal cells diverged earliest from the glial-restricted precursor cell, leaving oligodendrocytes and astrocytes to develop from a bipotential progenitor cell. Primitive neuroectodermal tumors (PNETs), medulloblastomas in the posterior fossa and pineoblastomas in the pineal gland, are believed to arise from a multipotential neuronal-glial stem cell.

Gliomas include astrocytomas (most common), oligodendrogliomas, mixed oligo-astrocytomas, and ependymomas. All categories are classified by the World Health Organization (WHO) into numeric grades of malignancy on the basis of histologic criteria: grades II to IV for astrocytoma and mixed oligo-astrocytoma and grades I to III for oligodendroglioma and ependymoma. It is not uncommon for low-grade gliomas to progress over time to a higher grade. Intermediate histologic grades are often referred to as “anaplastic”, and high-grade gliomas are termed “malignant”. A grade IV malignant astrocytoma is also known as a “glioblastoma multiforme” (GBM; see Figure 30-9A).

In general, prognosis for patients with gliomas is related to the histologic grade of the tumor, functional clinical status (Karnofsky Performance Status), and patient age (younger do better) in descending order of importance. GBM is one of the most malignant tumors of the brain. Median survival with surgery-fractionated radiotherapy and chemotherapy is only 12 to 13 months, with only 12% alive at 2 years and 2% to 5% alive 5 years after diagnosis. Recently, clinical trials of concomitant temozolomide chemotherapy during radiotherapy and continuous temozolomide chemotherapy after radiotherapy have been completed and these

have shown an improved median survival as well as an increase in 2-year survival to 20%. Low-grade, anaplastic, and malignant oligodendrogliomas have now been shown to respond well to chemotherapy with either PCV (procarbazine, CCNU, and vincristine) or temozolomide. For malignant gliomas, molecular biomarkers are becoming increasingly important for estimating prognosis as well as selecting therapy. Examples include loss of heterozygosity on chromosomes 1p and 19q, which predicts chemoresponsiveness of oligodendrogliomas, and methylguanine O'6'-methyltransferase promoter methylation, which predicts the accentuated responsiveness of anaplastic astrocytoma and GBM (WHO grades III and IV) to concomitant temozolomide and fractionated radiotherapy.

Unlike other malignancies in the body, gliomas rarely metastasize. They have a tendency to recur locally (95% recur within 2 cm of the original resection cavity), but also show a remarkable tendency for individual tumor cells to display impressive migratory and tissue invasion potential. Preferential pathways for invasion and migration include functional white matter connections of the area of the brain where the tumor developed as well as along the basement membranes of blood vessels and the ependymal lining of the ventricles. It is this tendency toward diffuse normal functional tissue invasion that frustrates surgical attempts at more radical cure. CSF spread is most common with PNETs and ependymomas, but can rarely occur in other gliomas late in their clinical course.

Primary Central Nervous System Lymphoma

The incidence of PCNSL is rising, presumably because of the rising incidence of HIV infection in the world. In the United States, 50% of PCNSL is now associated with AIDS. The majority of PCNSL is B cell in origin. When it is diagnosed, it is important to check the patient's fundi, because up to 20% will have associated involvement of the eye. PCNSL is a nonsurgical disease that has an excellent and dramatic initial imaging response to either chemotherapy or fractionated radiotherapy. Unfortunately, this response is not durable over the long term. Surgery is usually limited to stereotactic needle biopsy. Currently, chemotherapy is usually tried first in an attempt to delay the potential cognitive side effects of radiotherapy, especially if intrathecal chemotherapy is used along with systemic chemotherapy. Intrathecal CSF therapy is indicated if CSF cytology is positive or if the ventricular lining or meninges is obviously involved on MRI scan.

Extraparenchymal Benign Tumors

Meningiomas are benign tumors that arise from arachnoid cap cells (see Figure 30-9E). They are multiple in about 10% of cases and can rarely be associated with genetic conditions such as neurofibromatosis type 2 (chromosome 22) or meningiomatosis. They can arise from either the dura of the convexity, the dura of the falx or tentorium, the dura of the skull base, or the arachnoid cap cells in the choroid plexus of the ventricles. They can directly involve adjacent bone (hyperostosis). Because they arise from the dura, meningiomas have an ECA blood supply via meningeal branches. Meningiomas are benign 92% of the time, anaplastic 6% of the time, and malignant 2% of the time. Benign meningiomas can be cured with SR, but this requires resection of all the tumor, all the attached dura, and all the adjacent bone (Simpson grade 1 resection). Neuroimaging recurrence rates are 15% to 20% at 10 to 20 years for patients where Simpson grade 1 or 2 resection can be achieved. Recurrence rates are very high for Simpson grades 3 to 5 resections. Endovascular embolization preoperatively can assist with limiting surgical blood loss. Additional alternative therapies include stereotactic radiosurgery if the tumor is small enough and sufficiently distant from the optic nerve and chiasm and

standard fractionated radiotherapy. Certain tumor locations and/or structural involvements limit the ability to achieve a Simpson grade 1 or 2 resection, including cavernous sinus involvement, involvement of the posterior two-thirds of the sagittal sinus, and involvement of the torcula or transverse sinus. In these cases, subtotal SR followed by stereotactic radiosurgery for the residual tumor in the high-risk area is an alternative treatment strategy that maximizes the preservation of neurologic and cranial nerve function. Fractionated radiotherapy is advisable in all cases of anaplastic and malignant meningioma, even after complete SR. Chemotherapy with hydroxyurea has been utilized for patients with malignant meningioma with some degree of success in a subset of responsive patients.

Vestibular schwannomas are the most common cranial nerve schwannoma. Unilateral tumors are sporadic, whereas bilateral vestibular schwannomas are diagnostic for neurofibromatosis, type 2. These tumors arise from Schwann cells of the vestibular nerve at or inside the internal auditory canal (Figure 30-11). The patient usually has a history of unilateral tinnitus with vertigo that disappears as the vestibular nerve is destroyed. As the tumor grows into the cranial cavity at the cerebellopontine angle, pressure on the auditory nerve eventually leads to deafness, which usually begins as preferential high-frequency hearing loss on the audiogram. The function of the adjacent, equally stretched facial nerve (motor) is preserved until very late in the course. Unilateral sensorineural hearing loss with impairment of taste on the same side is highly suggestive of vestibular schwannoma. As the tumor grows, it involves the fifth cranial nerve with facial numbness and eventual loss of the corneal reflex. Ultimately, cerebellar signs (staggering gait, veering toward the side of the lesion) and ninth and tenth cranial nerve deficits (i.e., hoarseness, dysphagia, aspiration) occur. Microsurgical treatment options include resection by way of a retrosigmoid, translabyrinthine, or middle cranial fossa approach. Hearing can be spared only by way of the retrosigmoid or middle cranial fossa approach, but the latter approach can be used only for very small tumors. Microsurgical cranial nerve preservation rates vary according to tumor size and the experience of the individual. Stereotactic radiosurgery is an alternative to microsurgical resection for tumors 3.5 cm or less in diameter. Ten-year neuroimaging control rates for current tumor doses are 95% for unilateral vestibular schwannomas. Cranial nerve preservation rates exceed those of microsurgery for all but the smallest intracanalicular tumors. Fractionated stereotactic radiotherapy has been tried in an attempt to further improve hearing preservation rates, but current results do not exceed those achievable with gamma knife stereotactic radiosurgery, and the long-term durability of tumor control rates with fractionation for vestibular schwannomas is currently unknown.

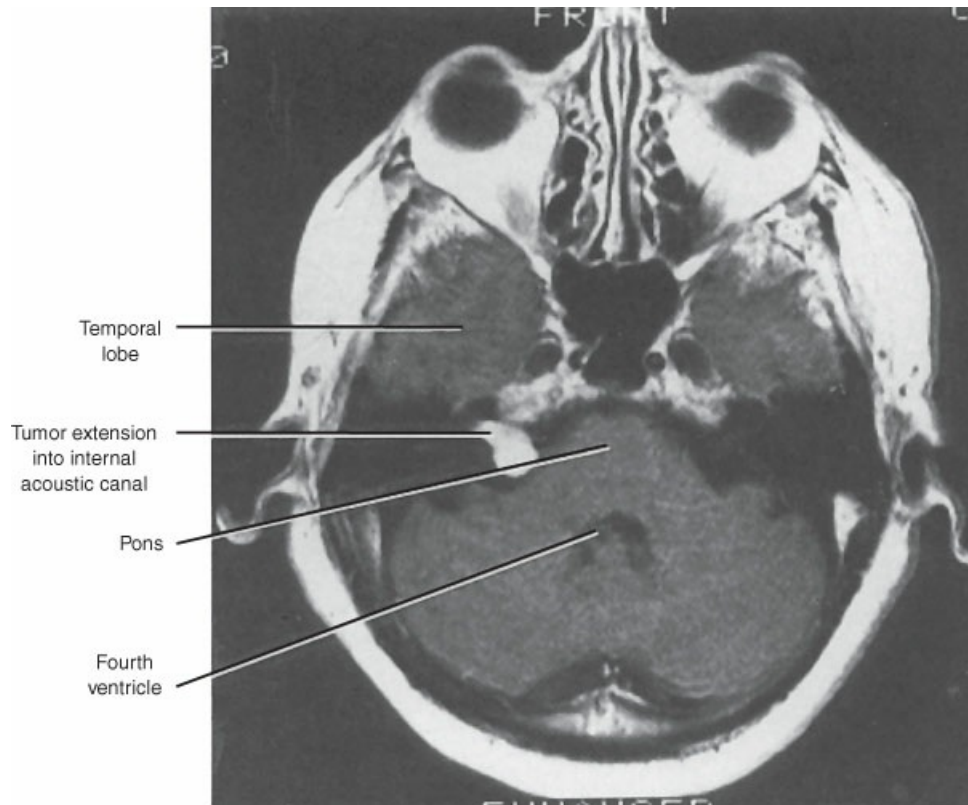

Figure 30-11 Enhanced magnetic resonance imaging showing an acoustic neuroma. (From Lawrence PF. *Essentials of Surgical Specialties*. 3rd ed. Philadelphia, PA: Lippincott Williams & Wilkins; 2007.)

Pituitary adenomas can be functional (hormone secreting) or nonsecretory. They are classified as either microadenomas (<1 cm diameter) or macroadenomas (≥ 1 cm diameter). Most secretory adenomas are diagnosed while they are still microadenomas because of the presence of hormone-related symptoms such as menstrual irregularities, galactorrhea, frontal sinus bossing, enlargement of hands and feet, and coarseness of facial features. Most nonsecretory tumors are not diagnosed until they become macroadenomas and cause visual symptoms from downward pressure on the optic chiasm (bitemporal hemianopsia) or cranial nerve symptoms from invasion of the cavernous sinus (Figure 30-12). Rarely, pituitary tumors present with sudden-onset headache, visual loss, and Addisonian crisis from sudden pituitary infarction or hemorrhage (pituitary apoplexy).

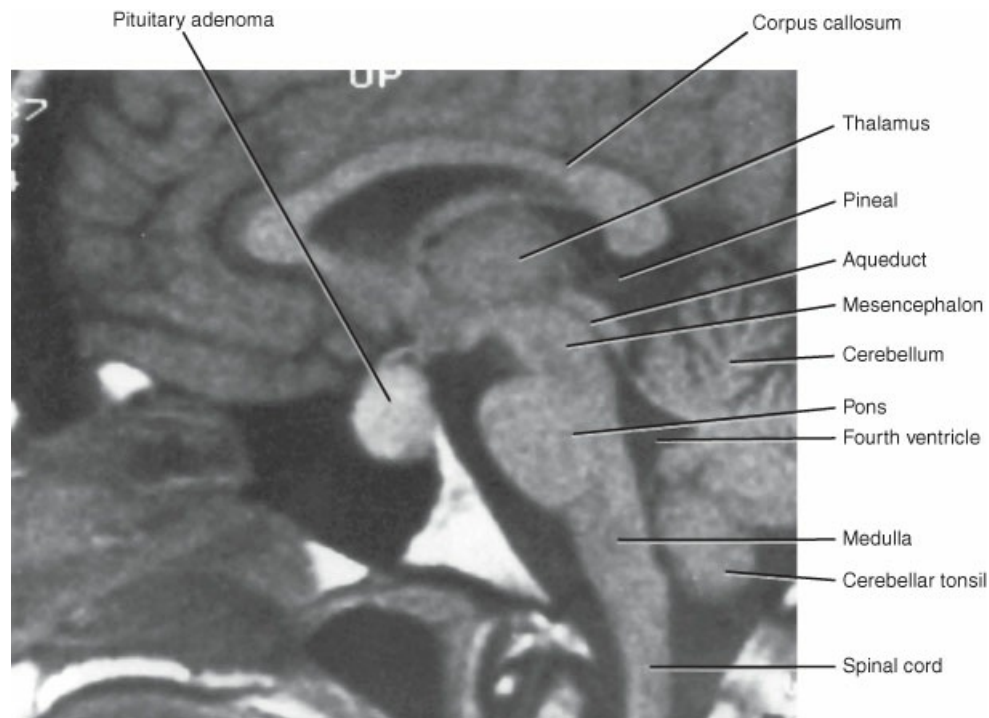

Figure 30-12 Midsagittal enhanced magnetic resonance imaging showing pituitary adenoma. (From Lawrence PF. *Essentials of Surgical Specialties*. 3rd ed. Philadelphia, PA: Lippincott Williams & Wilkins; 2007.)

The most common functional tumor of the pituitary is prolactinoma, which causes amenorrhea-galactorrhea syndrome in women and impotence in men. Somatotrophic tumors secrete excess growth hormone and cause acromegaly. In addition to coarsened features, prognathism, and hand and foot growth, patients have hypertension, diabetes mellitus, and myopathy, including cardiomyopathy. Corticotrophic tumors secrete adrenocorticotrophic hormone (ACTH) and cause Cushing's disease (see discussion of Cushing's disease and syndrome in Chapter 19). In addition to truncal obesity, buffalo hump, striae, and easy bruising, these patients have hypertension, diabetes mellitus, and myopathy. These changes are caused by an excess of circulating cortisol because of an excess of circulating ACTH. Gonadotrophic tumors secrete follicle-stimulating hormone or luteinizing hormone. They are rare and cause sterility, loss of libido, and impotence.

Many secretory pituitary tumors can be treated medically (bromocriptine for prolactinoma, somatostatin for acromegaly, and ketoconazole for Cushing's disease) with both hormone reduction and some tumor shrinkage. Unfortunately, because these tumors require life-long therapy, some patients become intolerant of the drug and others are concerned with preserving fertility. In these settings, consideration should be given to either microsurgical or endoscopic transsphenoidal approach for tumor resection. Apparent complete removal of the microadenoma is accomplished in approximately 85% of cases. The recurrence rate is approximately 20% after 5 years. Hormonal cure is less common and approaches only 50% to 60% at 5 years.

For macroadenomas, SR affords the opportunity to decompress the optic pathway, often leading to dramatic visual improvement, which can usually be accomplished transsphenoidally. Craniotomy is generally reserved for rare firm and adherent tumors and for extensions of the tumor lateral to the ICA or up into the root of the sylvian fissure. For pituitary adenomas, stereotactic radiosurgery is usually reserved for cavernous

sinus residual disease, recurrence, or cases in which the patient refuses open surgery and there is at least 2 mm of space separating the top of the tumor from the optic pathway. SR is extremely effective at controlling tumor growth and has, for the most part, replaced fractionated radiotherapy for recurrent or residual disease. It is less successful at normalizing hormonal secretory syndromes. Hormone normalization requires a higher stereotactic radiosurgery tumor dose and is successful only approximately 30% to 40% of the time by 3 years after therapy. The risk of hypopituitarism varies according to the ability to visualize and spare the normal gland and stalk during stereotactic radiosurgery.

Cerebral Infection

Cerebral infection is quite common worldwide as a cause of cerebral mass lesions. Although the most common intracranial mass lesion in the United States is tumor, in Mexico, it is a parasitic infection known as “cysticercosis” and in India, it is tuberculoma. Even in the United States, infectious bacterial meningitis is common in the pediatric age group and among young people clustered together for the first time (e.g., schools, military barracks). Primary CNS viral infection is the rule rather than the exception in HIV-positive patients. Infections can be characterized by their organism of origin (e.g., bacterial, fungal, viral, parasitic, and prion). Although specific medical antimicrobial therapy is the mainstay of treatment, surgery occasionally plays a role in helping with confirming the correct diagnosis, as well as managing the complication that can arise from disease progression or evolution.

Meningitis, Tuberculosis, and Subdural Empyema

Community-acquired, infectious bacterial meningitis most commonly arises from *Streptococcus pneumoniae* (pneumococcus), *Haemophilus influenzae*, *Neisseria meningitidis*, and *Staphylococcus aureus*. The disease is most commonly seen in children, young adults newly collectively domiciled, and in the elderly. *H. influenzae* is the most common organism in young children, *N. meningitidis* and *S. pneumoniae* are the most common in adolescents and young adults, and *S. pneumoniae* is the most common in the elderly. Gram-negative bacilli such as *Escherichia coli* and *Klebsiella pneumoniae* should be considered in infants (<1 month of age). Acute suppurative meningitis can lead to an altered level of consciousness, cerebral edema, seizures, central and cortical venous thrombosis, and hydrocephalus. It can lead, rarely, to subdural empyema.

Tuberculosis can manifest as cerebral mass lesions (tuberculoma or tuberculous abscess) or tuberculous meningitis. Tuberculous meningitis tends to be much more clinically indolent and insidious than pyogenic bacterial meningitis. It tends to affect the basal arachnoid cisterns with basal meningitis and can also lead to hydrocephalus.

If postmeningitic hydrocephalus is bacterial in origin, it is treated with external ventricular drainage until the infection is cleared, at which time a permanent ventriculoperitoneal shunt may be necessary if the hydrocephalus has not resolved. Hydrocephalus from tuberculous meningitis usually requires placement of a ventriculoperitoneal shunt even before the infection is cleared. Antituberculous agents are administered throughout the perioperative and postoperative period, and the infection can take 12 to 18 months to clear.

Subdural empyema is an emergent neurosurgical condition. These patients appear ill and febrile. They often have recurring or refractory seizures, despite antibiotics and anticonvulsants. CT scans and MR scans usually show an enhancing subdural fluid collection. MR is superior to CT for detecting subdural empyema

because the volume of fluid collection can be subtle and MR can directly image in the coronal plane. Treatment is urgent surgical evacuation of the purulent matter and continued antibiotics. Evacuation can usually successfully be performed with irrigation between strategically placed burr holes, and conversion to craniotomy for fenestration of loculations is rarely necessary. Subdural empyema is a very serious clinical condition. Despite surgical intervention and aggressive medical therapy, mortality rates approach 21% to 35%. Seizures occur in the first few postoperative days in almost 50% of cases. The long-term, serious, disabling morbidity rate is reported to be approximately 20%.

Cerebral Abscess

Pyogenic brain abscesses evolve over approximately a 2-week period. At first, localized cerebritis occurs with the inoculation of bacteria into the brain. As polymorphonucleated white blood cells (WBCs) and lymphocytes invade, necrosis progresses centrifugally. Initially, the process is not walled off, and cerebral edema is maximal. Approximately 10 days later, a reticulin matrix develops and walls off the central zone of necrosis (pus) and inflammation. Two weeks or more after inoculation, a mature collagen wall forms around the pus. Intracranial abscesses are usually found in the cerebrum, but may also be found in the cerebellum. In approximately 80% of cases, the source of infection is identifiable. Previous surgery and penetrating head trauma account for approximately 10%. Another 20% are extensions from adjacent localized cranial infections (e.g., sinusitis, mastoiditis, dental infection). A further 20% have a cardiac source (e.g., valvular or congenital heart disease). In congenital heart disease, right-to-left shunts and pulmonary AVMs are common predisposing causes because they bypass the filter of the lungs. Hematogenous spread from infected loci elsewhere in the body accounts for 30%. Another 5% of cases (rapidly increasing in number) occur in patients who are immunocompromised because of organ transplants or AIDS.

The cause of infection depends on the source. Multiple organisms are common. Abscesses that arise after surgery or penetrating trauma are usually caused by *S. aureus*, *Staphylococcus epidermidis*, or *Streptococcus*, although Gram-negative infections are increasing. Brain abscesses that arise from distant hematogenous sources, as well as paranasal sinus, mastoid, or inner ear infections, are usually caused by anaerobic *Streptococci*, although *Bacteroides* or other species are often present as well. Many cerebral abscesses are polymicrobial (and should be assumed to be so) and treated with empiric broad-spectrum aerobic and anaerobic, as well as Gram-positive and Gram-negative, antibiotic coverage until disproven by aerobic and anaerobic cultures.

The classic symptoms of brain abscess are headache, fever, and focal neurologic deficits. However, this triad is found in fewer than 50% of patients. Headache is the most common symptom (70% to 90%) and may be accompanied by nausea and vomiting. Fewer than 50% of patients have fever, which is usually low grade. There is usually little elevation of the sedimentation rate or peripheral WBC count. An abscess acts like any other cerebral mass lesion with surrounding vasogenic edema. Increased ICP can cause obtundation or confusion. Focal neurologic deficits depend on the location of the abscess. Seizures occur in approximately 30% of cases. Symptoms are those of a brain tumor, but evolve more rapidly; 75% of patients have symptoms for less than 2 weeks. Intraparenchymal abscesses tend to extend toward the ventricles. Intraventricular rupture, increased ICP, and local brain destruction are the major causes of disability and death.

Evaluation of the patient with headache and neurologic change begins with the realization that the suspected mass lesion could be a brain abscess or tumor. A history or finding of sinus, middle ear, lung, or

other infection; recent head trauma; or cranial surgery is sought. Inquiry and examination should include the possibility of rheumatic and especially congenital heart disease, previous cardiac surgery, hemoptysis, immune compromise, or drug abuse. The presence of one or more of these factors suggests brain abscess rather than brain tumor. Fever should alert the examiner to the possibility of brain abscess, but its absence should never lead the examiner to dismiss the diagnosis.

Brain scans have helped decrease the mortality rate from 30% to 40% to approximately 5% to 10%. CT or MRI scanning permits rapid diagnosis, localization, and identification of multiple abscesses. A uniform thin, enhancing wall surrounding a low-density core (see Figure 30-9D) suggests, but does not prove, the diagnosis. LP has little role in diagnosis or management because it decreases the pressure beneath a mass lesion and encourages transtentorial herniation. Further, the CSF is usually sterile, with few or no WBCs, unless the abscess is a secondary complication of bacterial meningitis (rare). In a significant number of patients, aggressive antibiotic therapy alone will resolve the infectious process in cerebritis, immature abscesses, and abscesses <1 cm in diameter. Trials of primary medical therapy should be carefully monitored by serial neurologic and neuroimaging examination to confirm evolution toward resolution. Surgical intervention is performed for patients with larger, mature lesions and for patients with small lesions or immature abscesses that progress despite aggressive primary medical management.

Stereotactic aspiration (see Figure 30-10) under local anesthesia has evolved into the treatment of choice for brain abscess, particularly if the abscess is not readily accessible, is small, is associated with congenital heart disease that makes general anesthesia risky, or there are multiple lesions. Each lesion is punctured by a needle or catheter, and the contents are aspirated and sent for aerobic, anaerobic, fungal, and acid-fast bacilli cultures. Care is taken to aspirate slowly and gently and not to withdraw more than 50% of the preoperatively calculated volume of each lesion for fear of precipitating a hemorrhage from the collapsing wall, which contains fragile neovascularity. A drainage catheter is left in each abscess cavity and connected to gravity drainage to allow the abscess to spontaneously drain out any remaining pus over the next few days. The catheters are gradually withdrawn every day, over several days, once spontaneous drainage stops. Using this technique and culture-directed antibiotics, more than 90% of bacterial abscesses can be cured without disrupting the surrounding brain tissue. Open surgery is now usually reserved for cases of stereotactic failure, abscess recurrence, or those in which a skull-base defect with fistula is presumed to be the cause, thus requiring primary repair to prevent recurrence. Corticosteroids are usually reserved for patients who have significant and symptomatic mass effect and edema, because steroids will also suppress the patient's immune response.

Chiari Malformations

Chiari malformations are congenital abnormalities of posterior fossa. Cerebellar development is characterized by an extension of cerebellar tissue (the tonsils) through the foramen magnum to obstruct normal CSF flow, inhibit normal instantaneous equilibration of CSF pressures between the cranial and spinal CSF compartments, and place pressure on the dorsal medulla and upper spinal cord, which can become symptomatic. Disruption of CSF flow and pressure equilibration dynamics can lead to secondary spinal cord or brainstem syrinx formation, which can also be symptomatic.

Chiari I malformation is characterized by tonsillar displacement >5 mm through the foramen magnum

into the spinal canal. In severe cases, the end of the tonsils can be as low as the C2 or C3 level. It is associated with a reduced posterior fossa compartment volume, a low insertion of the torcula onto the skull, and a steepened tentorial angle rising up to the tentorial incisura. Syringomyelia is common with significant caudal displacement of the tonsils but rare in minor cases (Figure 30-13). Chiari I malformations usually do not become symptomatic until adolescence or adulthood unless symptoms from an associated spinal cord syrinx (e.g., scoliosis) or tethered cord syndrome supervene during a growth spurt. Symptoms are broad and can include varying combinations of posterior occipital headaches radiating upward (usually worse with Valsalva maneuvers), tinnitus, hearing loss, imbalance, oscillopsia from nystagmus, hiccups, nausea, dysphagia, hoarse voice, dysarthria, and bilateral hand numbness (presumably from dorsal pressure on the gracilis and cuneatus nuclei in the upper spinal cord at the top of the dorsal columns).

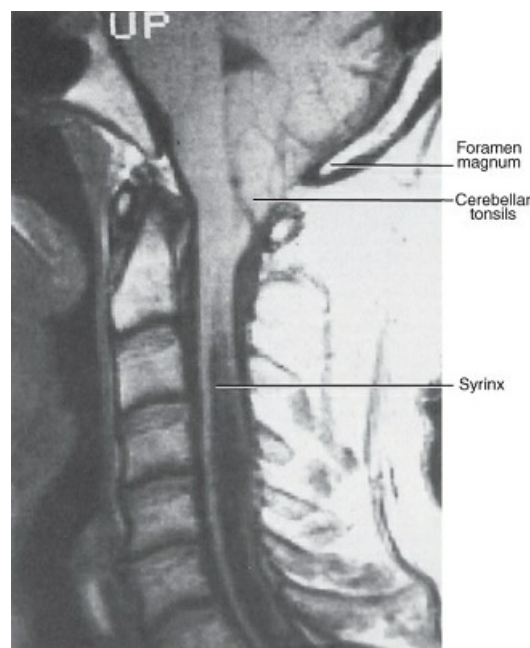

Figure 30-13 Magnetic resonance imaging showing a Chiari I malformation. (From Lawrence PF. *Essentials of Surgical Specialties*. 3rd ed. Philadelphia, PA: Lippincott Williams & Wilkins; 2007.)

Chiari II (Arnold-Chiari) malformation is uniquely associated with myelomeningocele. In addition to reduction in posterior fossa volume, this syndrome is associated with intrinsic congenital migrational abnormalities of the brain stem including tectal beaking and actual physical kinking of the medulla. The brain is maldeveloped, with hypoplasia of the lower cranial nerve nuclei as well as cerebellar and cerebral microgyria and heterotopias common. Hydrocephalus occurs because the fourth ventricular outlet foramina are obstructed and because aqueductal stenosis is common. Syringomyelia may occur as well. Both the tonsils and lower vermis of the cerebellum can descend down into the spinal canal and the caudal extent of descent can reach inferiorly as low as C3–C5. The onset of symptoms from Chiari II malformation may occur in infancy, childhood, or even adult life. In infants, symptoms include opisthotonos (extensor posturing with arched spine), difficulty swallowing, regurgitation, stridor, and apnea. In children and adults, the manifestations are classified as brainstem (dysphagia, bulbar speech), cerebellar (nystagmus, oscillopsia), and upper motor neuron (hemiparesis, quadriparesis). In addition, syrinx, if present, can become symptomatic and cause lower motor

neuron weakness in the upper extremities. The patient may also have a hanging sensory deficit over the shoulders that can extend to the arms and chest, sparing the lower body. With Chiari II malformations, urgent surgery is necessary to decompress the brain stem and reopen the foramen magnum CSF pathways as soon as the patient develops the first symptom, however slight. Multiple studies have now shown that once patients become symptomatic, syndrome progression can be rapid, and once function is lost, it is not likely to be recovered after subsequent decompression. Emphasis needs to be placed on preventing dysfunction in Chiari II patients, especially when they are infants and small children.

Epilepsy

Epilepsy is a condition involving repeated seizures over time. Idiopathic epilepsy usually presents in childhood. New-onset seizure in an adult should prompt a thorough workup to rule out cerebral mass lesion (e.g., tumor, AVM, or abscess) or drug or alcohol abuse. Epilepsy can be considered to be lesional (i.e., related to an image-defined mass lesion such as tumor, heterotopia, AVM, or abscess) or idiopathic. Idiopathic epilepsy is usually associated with primary neuronal focus that has developed a tendency toward electrical irritation and autonomous electrical activity. It can result from areas of prior brain injury where neurons become trapped in gliosis or scar (e.g., prior head injury, encephalitis, meningitis, brain surgery) or can be an area of stunted CNS development (e.g., mesial temporal sclerosis). Seizures can be simple partial, complex partial, partial with secondary generalization, or generalized (grand mal or petit-mal/absence). Most epilepsy is controllable with anticonvulsant therapy, and different medications work best for different types of seizures. Occasionally, multiple agents are required to control the disorder.

It is only when epilepsy becomes intractable and is significantly disabling to the patient that primary epilepsy surgery is considered. Intractability can be a slippery concept, but generally implies that adequate dose trials of at least three appropriate anticonvulsants for the particular seizure type have been tried, either singly or in combination, without success. Evaluation of a patient for potential epilepsy surgery involves standard diagnostic surface EEG and video-EEG monitoring to carefully confirm the type of seizure. MR neuroimaging is also used to assess anatomy and rule out structural lesions. Functional testing is used to localize speech function and hemispheric dominance. Formal neurocognitive testing is often performed as a baseline for postoperative comparison. If seizure focus localization cannot be adequately assured with standard EEG, then invasive three-dimensional monitoring with either subdural electrode grids, stereotactically implanted depth electrodes, or both may help confirm and define the precise point of seizure origin. The appropriateness of the patient for primary epilepsy surgery and the actual type of surgery attempted is usually decided by multidisciplinary epilepsy team consensus. Even if primary epilepsy surgery is not thought to be of help, some seizure control improvement can sometimes be obtained with surgical insertion of a vagal nerve stimulator.

Primary epilepsy surgeries include standard temporal lobectomy, selective amygdalohippocampectomy, cortical resections guided by intraoperative electrocorticography, partial corpus callosotomy, subcortical disconnections, and functional hemispherectomy. Patients may undergo only one surgery or may receive a series of incrementally more invasive procedures in an effort to do the minimum necessary to control the epilepsy. With carefully selected patients, a modern multidisciplinary epilepsy team can be expected to achieve epilepsy cure (no seizures, off all anticonvulsants) in up to 50% of patients. An additional group is either

seizure-free or significantly controlled with continued anticonvulsant use. Overall, at least 70% to 80% of selected patients can expect significant benefit from the process. The effect on quality of life as well as subsequent cognitive function is very significant. Unfortunately, it is estimated that <20% of patients who are potential candidates for epilepsy surgery are currently referred to an epilepsy center for surgical evaluation.

Movement Disorders

Movement disorders are usually related to abnormalities localized to the corpus striatum, the thalamus, and the subthalamic and red nuclei. Surgically treatable conditions include hemifacial spasm (HFS), Parkinson's disease, other tremors of various types, dystonia, and athetosis.

HFS is a progressive disorder of the facial nerve and facial nerve nucleus that leads to unilateral rhythmic facial twitching of the facial musculature. It usually starts around the eye and then progresses over time to involve the lower face (in rare atypical situations, the reverse is true). Eventually, the spasms progress to involve the platysma and frontalis muscles. Tonus phenomenon occurs when the syndrome is severe. It consists of a titanic burst of repetitive muscle contractions without intervening relaxation that can grip the side of the face and hold it in a unilateral forced grimace smile while the eye is unable to open. Medications do not work for HFS. Peripheral injections of botulinum toxins can temporarily mask the muscle twitches in mild cases, but it does not prevent syndrome progression. Furthermore, chronic repetitive injections are required, there is a risk of epiphora, and injections in the lower face can lead to unwelcome facial weakness. Posterior fossa cerebellopontine angle exploration with microvascular decompression (both arteries and veins) of the centrally myelinated portion of the facial nerve as it leaves the brainstem (root entry zone) leads to a permanent cure of HFS in 80% of patients treated by an experienced surgeon.

With time, Parkinson's patients become refractory to pharmacologic agents and begin a progressive course of deterioration with worsened tremor, increased rigidity and bradykinesia, and changing on-off intervals. Stereotactic neurosurgical interventions can provide assistance when patients become refractory to medications. Stereotactic lesioning of select areas of the globus pallidus (pallidotomy) and thalamus (thalamotomy) can provide relief for both rigidity and tremor. More recently, efforts at selective thalamic stimulation after stereotactic insertion of stimulator electrodes have moved to the forefront for this condition. Stimulators have fewer complications, are reversible (they can be turned off), and are programmable in order to customize and titrate the desired response.

Dementia

Most causes of dementia are not surgically reversible. Normal pressure hydrocephalus (NPH) is an exception.

NPH is a clinical condition in which symmetric ventricular enlargement on CT or MR scan with normal ICP with diagnostic LP is associated with a triad of symptoms (gait disturbance, incontinence, and dementia) that improve or resolve with CSF diversion by ventriculoperitoneal (VP) shunting. They tend to occur in the order listed and tend to resolve in the same order. Once true dementia is present, the syndrome is advanced and complete resolution is rarely possible.

NPH must be distinguished from ex vacuo ventriculomegaly resulting from gradual brain loss (due to multiple ischemic insults, previous traumatic injuries, primary neurodegenerative disorder, or a combination of these three). This distinction is important because placing a VP shunt in an elderly patient with ex vacuo

ventriculomegaly carries reported complication rates of between 20% and 50%, with subdural hygromas and hematomas being the most common. Attempts to diagnose those who truly have NPH (symptomatic, shunt-responsive ventriculomegaly) from those with ventriculomegaly from other causes have included high CSF volume LP “tap tests,” radionuclide CSF cisternograms, and MR CSF flow studies. None of these studies has proven to have an acceptable positive and negative predictive value. The situation is compounded by a very high placebo effect and anticipational bias for patients and families (particularly with the LP tap test), as well as a high evaluator bias on the part of the neurosurgeon or the neurologist.

The key to understanding patient selection with NPH is realizing that the syndrome must be shunt-responsive. Therefore, the best test will either be a shunt or will accurately mimic a shunt. There are now two independent studies demonstrating that administering an ambulatory lumbar drainage test will correctly identify those patients who have a >90% chance of therapeutic response with placement of a permanent shunt. The test involves placing a lumbar drain and setting it to withdraw CSF at VP shunt rates while the patient is independently evaluated for gait by a physical therapist (with video gait analysis and balance master objective testing) as well as for cognitive function by a speech therapist (using validated testing instruments) on a daily basis for 3 days. This test is currently the gold standard for assessing patients for NPH.

Although others have relied on empiric VP shunting, this practice is reported to have a high complication rate. Using a newer programmable shunt valve with the valve turned off at the time of insertion and then gradually turned on in an incremental manner over time may help reduce the risk over acute overdrainage with subdural hygroma and subdural hematoma formation. However, this has yet to be proven empirically. This newer technology will not eliminate or lower the small risk of parenchymal or intraventricular hemorrhage associated with insertion, the risk of subsequent shunt and CSF infection, or the risk of bowel complications.

SPINE AND SPINAL CORD DISEASE

Anatomy and Physiology

The spine develops segmentally from each somite during fetal development. It consists of seven cervical segments, twelve thoracic segments (each associated with a rib), five lumbar segments, and five sacral segments fused into one solid sacrum. It is composed of an anterior component that provides structural attachment for the axial skeleton and musculature, as well as the support necessary for upright ambulation. The posterior component serves a neural protective role. It consists of a spinal canal created by rings of bone extending posteriorly from each vertebral body (one pedicle and one lamina on either side) segmentally stacked upon one another (Figure 30-14). In between each segmental ring of bone is a neural foramen on each side through which passes the nerve root associated with each segment. Each vertebral segment can be considered a tripod with three joints. Anteriorly, the intervertebral disc serves as both a joint and an axial shock absorber. Posteriorly, paired facet joints on either side connect the pedicles and lamina above and below. The majority of cervical rotation occurs between C1 and C2 as well as between the occiput and C1. The majority of cervical flexion and extension occurs between C2 and T1. The majority of thoracolumbar flexion occurs at T12–L2, whereas the majority of lumbar extension occurs at L4–S1. Both the cervical and lumbar segments have a natural lordosis, whereas the thoracic spine has a gentle kyphotic curve.

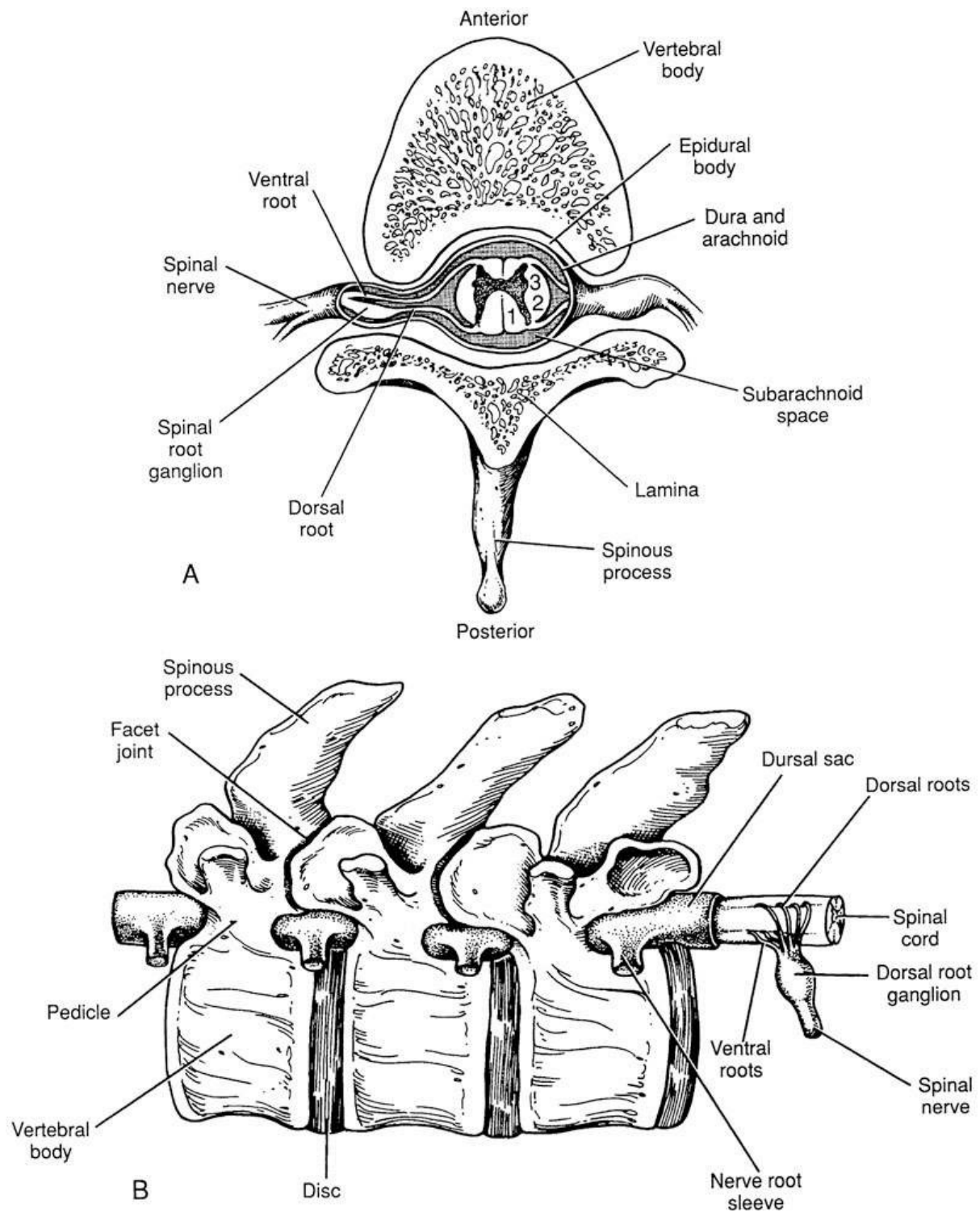

Figure 30-14 A, Spinal cross-section. 1, Posterior column (position and vibration sense); 2, posterolateral column (motor); 3, anterolateral column (pain and temperature). B, Lateral view of the vertebral column and its contents. (From Lawrence PF. *Essentials of Surgical Specialties*. 3rd ed. Philadelphia, PA: Lippincott Williams & Wilkins; 2007.)

From a biomechanical stability standpoint, the spine can be considered to have three columns in the sagittal plane. The anterior column consists of the anterior longitudinal ligament and the anterior two-thirds

of the vertebral body and disc. The middle column consists of the posterior one-third of the vertebral body and disc as well as the posterior longitudinal ligament. The posterior column consists of the paired facet joints and the interspinous ligament (extending between the spinous processes at each level). In general, a traumatic injury to the spine is considered to be unstable if it anatomically disrupts two of the three spinal columns.

The spinal cord continues down to the osseous L1–L2 level, at which point it ends in a terminal fibrous filum that tethers it to the sacrum (filum terminale). From L2 down to S5, the lower spinal nerve roots continue downward within the dura of the spinal canal to the level of their foramen and exit as the cauda equina. The spinal cord extends from the foramen magnum to the lowest lumbar level in the newborn. As the child matures, the greater growth rate of the spinal canal causes relative ascent of the spinal cord within the canal. By adulthood, the tip of the cord reaches only as far as the top of L1–L2. If the cord is tethered at its distal end during development, it is stretched as the child grows. Neurologic deficit can result.

Unlike the brain, the spinal cord has white matter tracts on its outer surface with the gray matter internally. Each cord segment is bilaterally symmetric and innervates a specific body segment (dermatome, sclerotome, and myotome) through its paired segmental nerves. The lemniscal sensory pathway (vibration and joint position sense) runs dorsally in the dorsal columns. The pyramidal tracts run laterally, and the spinothalamic tracts (pain and temperature sense) run anterolaterally on either side. Each segment relays the sensory information that it receives from its dorsal nerve roots up to the brain, through ascending reticular and lemniscal systems. Correspondingly, the segmental motor output through the ventral roots is brought under voluntary control by descending suprasegmental systems to the motor neurons of each cord segment. The level and vector direction of any compressive spinal cord lesion can be determined from the relative involvement of these three tracts as well as the dermatome and myotome level determined by examination.

With degenerative spine disease (disc degeneration and herniation as well as facet arthropathy), symptoms can result from either spinal canal stenosis, spinal foraminal stenosis, or a combination thereof. In the cervical and thoracic spine, **spinal stenosis** leads to symptoms of chronic partial spinal cord compression (myelopathy). In the lumbar spine, stenosis impinges upon the cauda equina and leads to a condition known as “neurogenic claudication.” With neurogenic claudication, back pain, radiating leg pain, and other cauda equina nerve root symptoms manifest with ambulation and are relieved by rest and flexing at the waist to increase the lumbar canal midsagittal diameter. Foraminal stenosis, whether caused by compression by anterior disc herniation, anterior vertebral body osteophyte, and posterior facet joint osteophyte or by a combination of the three leads to pain, sensory loss, reflex change, and weakness signs and symptoms originating from the one nerve root affected (radiculopathy).

The blood supply to the spine comes from paired segmental arteries that accompany the nerve roots through each spinal foramen. The branch to the osseous segment penetrates the bone at the pedicle and then branches ventrally to supply the posterior three-fourths of the vertebral body as well as dorsally to supply the lamina, transverse process, and spinous process. This osseous vascular arrangement helps explain why metastatic tumors to the spine, which arrive as arterial emboli, tend to establish themselves initially within the pedicle of the spinal segment. Vertebral body or lamina involvement usually occurs by secondary extension. Blood supply to the spinal cord continues on to pierce the dura along with the nerve roots to supply the single anterior spinal artery (which runs in the ventral midline and supplies the anterior two-thirds of the spinal cord), as well as two smaller-paired dorsal spinal arteries that run over each dorsal column and together supply

the posterior medial one-third of the spinal cord. The spinal cord segmental arteries are not symmetric at each level. Generally, several dominant radicular arteries provide the majority of the blood flow. In the cervical cord, the dominant contributors are the bilateral VA contributions to the anterior spinal artery, which come off after dural penetration and before they take off from the PICA. In the lower spinal cord, the dominant radicular artery is called the “artery of Adamkiewicz.” It usually arises from the aorta on the left. It arises between T9 and T12 in 75% of patients and between T9 and L2 in 85% of patients. This artery is subject to injury with subsequent anterior spinal cord infarction during abdominal aortic aneurysm surgery. The vascular border zone between the major contributors to the anterior spinal artery (where the spinal cord is susceptible to ischemia in low flow states) is usually located at T4–T5.

Evaluation

Spinal cord neurologic evaluation includes both long-tract and segmental assessments. Long-tract evaluations include the following: (1) assessing the integrity of the pyramidal tracts and noting any upper motor neuron findings (increased tone, spasticity, hyperreflexia, and upper motor neuron pathologic reflexes such as extensor plantar response or Hoffman’s sign); (2) evaluating the upper and lower-extremity distal joints for lemniscal pathway function (vibration—128 Hz tuning fork and position sense); (3) evaluating the upper- and lower-extremity distal joints for spinothalamic function (pain-testing); and (4) evaluating for the presence of autonomic dysfunction (presence or absence of priapism as well as bowel bladder and sexual function). Segmental examination includes assessing the muscle groups, patches of skin sensation, and reflexes associated with each significant appendicular nerve root.

The brachial and lumbar plexuses mix nerve roots into peripheral nerves, so that muscles and reflexes have some overlap in impulse origin. To assist with segmental examination, there are a few rules for major nerve root contributions. The C5 nerve root is the only root supplying the rhomboid muscle and is the dominant root to the deltoid. It is the dominant root to the biceps reflex and supplies the skin on the upper outside of the shoulder (shoulder patch). The C6 nerve root is the dominant root to the brachioradialis muscle and reflex and supplies sensation to the first two fingers (six shooter). The C7 nerve root is the dominant root to the triceps muscle and reflex and supplies sensation to the middle finger (middle finger). The C8 nerve root is the dominant root supplying the intrinsic hand muscles (grip and finger abduction). It does not have a reliable reflex and provides sensation to the fifth finger (pinky). The L4 nerve root is the dominant root to the tibialis anterior (which dominates ankle dorsiflexion). It is the dominant root to the patellar reflex and supplies skin sensation on the medial calf down to the medial malleolus. The L5 nerve root is the dominant root to the extensor hallucis longus (great toe dorsiflexion). It does not have a reliable associated reflex and supplies skin sensation to the dorsal medial aspect of the foot (best tested in the first web space). The S1 nerve root is the dominant root supplying the gastrocnemius-soleus complex (controlling ankle plantar flexion). It is the dominant root to the Achilles reflex and supplies skin sensation to the ventral lateral aspect of the foot (best tested on the lateral aspect of the fifth toe).

Important clinical corollaries of these observations include noting that with the exception of C5, all C6–C8 nerve roots extend below the elbow to the fingers for sensation. Therefore, with the exception of C5, arm pain should not be referred to as a “radicular pain” unless it extends down the arm to the fingers. Likewise, all L4–S1 nerve roots extend below the knee to the calf or foot for sensation. Therefore, leg pain should not be

referred to as “radicular pain” unless it extends below the knee. Likewise, a straight leg raise test is not considered positive for L4–S1 nerve root stretch unless the pain produced radiates below the knee.

Anterior Spinal Cord Syndrome

Anterior spinal cord syndrome leads to bilateral dysfunction of the spinothalamic pathways and pyramidal tracts with sparing of the lemniscal pathways. This leads to upper motor neuron findings and pin sensation reduction or loss bilaterally below the level of the lesion with sparing of joint vibration and position sense bilaterally. The level affected is determined by the segmental dermatome, myotome, and reflex examination. The severity of compression and/or the depth of involvement are indicated by sparing versus dysfunction of the autonomic functions below the level of the lesion. Lesions that lead to variations of this syndrome include anterior spinal artery infarction, central disc herniation, ventral spondylotic myelopathy, spinal cord compression from a ventral meningioma, ventral compression from a spine tumor predominantly affecting the vertebral body, and ventral compression from an anterior canal burst fracture fragment.

Posterior Spinal Cord Syndrome

Posterior spinal cord syndrome leads to bilateral dysfunction of the lemniscal sensory pathways and pyramidal tracts with sparing of the spinothalamic pathways. This leads to upper motor neuron findings and vibration and joint position sense reduction or loss bilaterally below the level of the lesion with sparing of pin sharpness appreciation bilaterally. The level affected is determined by the segmental dermatome, myotome, and reflex examination. The severity of compression and/or the depth of involvement are indicated by sparing versus dysfunction of the autonomic functions below the level of the lesion. Lesions that lead to variations of this syndrome include posterior spondylotic myelopathy, dorsal epidural hematoma or abscess, spinal cord compression from a dorsal meningioma, dorsal compression from tumor metastasis to Batson’s plexus of epidural veins (e.g., lymphoma), or in-driven lamina fragment after spinal fracture.

Lateral Spinal Cord Syndrome

Also known as Brown-Séquard syndrome, lateral spinal cord syndrome leads to unilateral dysfunction of the lemniscal and spinothalamic sensory pathways as well as the ipsilateral pyramidal tract. This leads to ipsilateral upper motor neuron findings and vibration and joint position sense reduction or loss below the level of the lesion along with contralateral pin sensation reduction or loss below the level of the lesion. The level affected is determined by the segmental dermatome, myotome, and reflex examination. Careful pin examination may allow detection of a thin band of a suspended sensory level to pin testing at the specific level of the lesion in the spinal cord. The severity of compression and/or the depth of involvement are indicated by sparing versus dysfunction of the autonomic functions below the level of the lesion. Lesions that lead to variations of this syndrome include lateral disc herniation, spinal cord compression from a lateral nerve root schwannoma, and compression from a spine tumor predominantly affecting the pedicle of the vertebra.

Central Spinal Cord Syndrome

Lesions in the center of the spinal cord (intramedullary tumors, syringomyelia) cause a loss of pain and temperature sensation at and just below the level of the lesion. An island of hypalgesia lies suspended between regions of normal sensation. This loss is caused by injury to second-order fibers that cross from the root entry

zone to the contralateral anterior spinothalamic tract. As the lesion expands, the most medial aspects of the long fiber tracts are affected with spastic weakness, anesthesia, and dorsal column deficits that extend down from the level of the lesion.

Cauda Equina Versus Conus Medullaris Syndrome

Distinguishing between cauda equina and conus medullaris syndrome can be challenging. However, there are specific distinctions that can help. For example, cauda equina lesions are often associated with back or radicular pain, whereas conus lesions usually are not. Conus lesions are more likely to present suddenly with bilateral symptoms, whereas cauda equina lesions are more likely to present gradually and initially with unilateral symptoms. Both can lead to saddle sensory finding involving the sacral dermatomes bilaterally. However, cauda equina lesions are more likely to be asymmetric or unilateral, whereas conus lesions are more likely to exhibit sensory dissociation (sparing of the spinothalamic sensory pathway but not the lemniscal pathway, or vice versa). Cauda equina lesions are more likely to present with asymmetric motor loss, whereas conus lesions usually have symmetric motor loss. Autonomic findings are more common in conus lesions and tend to be present earlier than in cauda equina lesions. Common cauda equina syndrome lesions include large disc herniations, epidural hematoma or abscess, or intradural extramedullary tumor at the cauda equina level. Common lesions leading to conus medullaris syndrome include epidural hematoma or abscess, compressive epidural tumor, compressive canal bone fragment from a thoracolumbar burst fracture, and a myxopapillary ependymoma.

Neuroimaging

The same general comments and observations noted about CT and MR scanning in the cranial and cerebrovascular regions (and discussed in that section) apply to evaluation of the spine and spinal cord. MR is an excellent screening tool to assess the spine for canal mass, osseous spine tumor, disc herniation, spinal canal stenosis, and segmental foraminal stenosis. It is the imaging procedure of choice for assessing the spinal cord for diagnostic purposes, including, syrinx, tumor, or tethering, and for assessing the spine for infection or ligamentous injury. It is good at showing changes in vertebral body bone marrow and paraspinous soft tissue masses. CT scan is superior for assessing osseous fractures, facet joint alignment and integrity, and the presence of osteophytes, calcification of the posterior longitudinal ligament, or calcified spondylotic bars. CSF contrast myelography remains the best means of assessing nerve root sleeve CSF cutoff, confirming significant foraminal stenosis as well as assessing split spinal cord malformations. Spinal angiography remains the best means of detecting spinal AVMs or dural artery-venous fistulae. Each segmental spinal artery has to be individually and selectively sampled with the endovascular catheter in order to have a complete study. Plain spine films still have a role for the initial assessment of spine trauma and are a good screening tool for spine involvement with metastatic tumor. Bone scans are also an excellent screening tool for spine involvement with metastatic tumor as well as spine infection and compression fractures.

Spine Trauma

Spine trauma includes ligamentous injuries, spine fractures, fracture dislocations, acute disc herniations, and incomplete and complete spinal cord injury.

Trauma Evaluation

Spinal cord injury patients should be assessed to determine whether their injury is complete or incomplete, according to the long tract and nerve root schemas outlined in Table 30-4. Careful sacral examination is very important, because sacral sparing may be the only sign of an incomplete lesion and may go unnoticed if the sacral area is not carefully assessed. The presence or absence of priapism should be noted, and rectal tone, bulbocavernosus reflex, abdominal reflexes in all four quadrants, and the cremasteric reflexes should be carefully assessed. In addition to the neurologic examination, examination of the spinal column includes palpation for deformity, tenderness, and spasm as well as tests of mobility. Tests of mobility are performed only when radiographs confirm that no further injury would result from them. These tests include flexion, extension, rotation, and tilting of the neck and back.

TABLE 30-4 Potential Complications of Spinal Cord Lesions at or above Specific Levels

Level	Innervation	Potential Risks	Treatment
S2–S5	Sphincters	Retention, incontinence (urinary tract infection)	Bladder catheterization
L1–S2	Legs	Anesthesia and immobility (decubitus ulcers)	Careful, frequent positioning
T1–T12	Sympathetics	Temporary hypotension	Catecholamines
	Chest cage	Respiration (pneumonia)	Respiratory care
C5–T1	Upper extremities	Inability to perform self-care	
C3–C5	Diaphragms	Respiration (apnea, pneumonia)	Ventilatory assistance

Radiographs of the spine provide information about vertebral anomalies, displacement, destruction or remodeling, and disc space narrowing. Ninety percent of the diagnostic information gleaned from a simple A-P, lateral, and open-mouth trauma c-spine series is contained in the lateral view. It must have adequate technique and show the spine all the way down to the top of the T1 vertebral body. An additional swimmer's view is sometimes required to see this low. If no change is obvious, but the patient has significant symptoms or findings, or if some changes seem to merit further investigation, CT with coronal and sagittal reconstructions or MRI scan is performed. An alternate study is myelography, with or without subsequent CT scan. Myelography requires LP and may increase a neurologic deficit if the spinal canal is significantly compromised because of tumor or abscess. In these cases, no CSF is removed, and the amount of contrast material injected is small. Trauma myelography is now only rarely performed at most medical centers. If the patient has normal imaging studies and a normal examination but still has neck pain, dynamic flexion-extension views are obtained. If the patient cannot perform an adequate flexion-extension study because of muscle spasm, the cervical collar is left in place for 7 to 10 days. The patient is restudied once the spasms have reduced.

Stabilization

Patients are kept in a hard cervical collar until their cervical spine can be officially cleared, both clinically and radiographically. Clearing of a cervical spine requires a normal radiographic study (trauma series plain films or

a fine-cut CT scan with axial and coronal reconstructions), a normal exam, and a pain-free patient with a normal mental status, or a patient with persisting pain but with no abnormal motion on adequate dynamic films. Patients are kept on a long board until their thoracic and lumbar spines can be assessed with log rolling as well as screening A-P and lateral T-, and L-spine plain films.

Controversy currently exists as to whether incomplete spinal cord injury patients should be treated with either 24- or 48-hour high-dose methylprednisolone infusions. Both have been shown to lead to marginally statistically significant improvement of an extremely small magnitude compared with best supportive care without steroids in randomized clinical trials. However, the effect is very small in magnitude, barely reaches a significant level, and comes at the expense of a higher medical complication rate resulting from megadose steroid use. Currently, reasonable arguments can be made both for and against high-dose steroid use for trauma, and the determination is left to the responsible licensed staff physician whether or not to employ them. There is no proven role for high-dose steroids in patients with complete spinal cord injury or a currently asymptomatic adult patient (despite a history of transient extremity paresthesias that previously resolved) with a normal examination. Additional stabilization measures include bladder decompression with a self-retaining catheter, and maintaining oxygenation and systemic blood pressure. Systemic pressors such as dopamine are sometimes needed to maintain good spinal cord perfusion pressure in the face of a sudden loss of systemic vascular tone from neurogenic shock.

Spine Fractures

Spinal fractures include specialized fractures of the C1–C2 complex, fracture dislocations of the C3–C7 cervical spine, thoracic compression fractures, thoracolumbar compression and burst fractures, and lumbosacral fracture dislocations.

C1 (Jefferson) Fracture

A C1 Jefferson fracture is a fracture in two places of the atlas, usually caused by axial load injury. The fracture is inferred from lateral spreading of the lateral masses on open-mouth c-spine views. It is directly visualized on axial CT scan views. Forty percent of Jefferson fractures are associated with C2 fractures. Jefferson fractures rarely present with neurologic injury and usually heal with hard cervical collar immobilization for 3 months. After healing, the patient should be assessed with flexion-extension views to rule out C1–C2 instability from anterior C1–C2 ligamentous disruption.

C2 (Odontoid) Fracture

C2 odontoid fractures are transverse plane fractures through the stem of the axis that usually result from acute sudden extension as can occur when one falls forward like a tree trunk, with the forehead as the point of impact. Type II odontoid fractures occur right at the base of the odontoid peg. Type III fractures go down into the base of the body of C2, and type I fractures are avulsion fractures of the odontoid tip at the apical alar ligament insertion point. Type I and III lesions usually heal well with halo immobilization for 3 to 6 months. Type II odontoid fractures are more problematic. They have a high nonunion rate with halo immobilization because of tenuous vascular supply at this C1 and C2 somite fusion interface. Age plays an important role in determining the risk of nonunion. Generally, patients younger than age 40, who do not smoke and who have <4 mm fragment displacement, will likely heal with halo immobilization. For other patients, either halo

immobilization or operative fusion can be employed. Surgical approaches for this lesion include anterior odontoid lag screw fixation (if the transverse check ligament is assessed to be intact), bilateral posterior transarticular screw fixation, or posterior C1–C2 interlaminar fusion.

C2 (Hangman's) Fracture

C2 hangman's fracture (also known as C2 traumatic spondylolisthesis) is a bilateral pedicle fracture of C2, usually from acute hyperextension injury. Approximately 95% of these patients will be neurologically intact. The majority of these patients can be successfully treated with halo immobilization for 3 to 6 months. Rare cases with significant displacement and irreducible anterior angulation of the C2 on C3 may require operative fusion.

Subaxial C3–C7 Fractures

The majority of C3–C7 fractures are traumatic fracture dislocations (Figure 30-15). Exceptions are the clay shoveler's fracture, which is a stable isolated spinous process fracture resulting from hyperextension that usually heals well with a cervical collar. Another fracture dislocation is the anterior vertebral body corner tear-drop fracture, which also usually heals well with only collar immobilization.



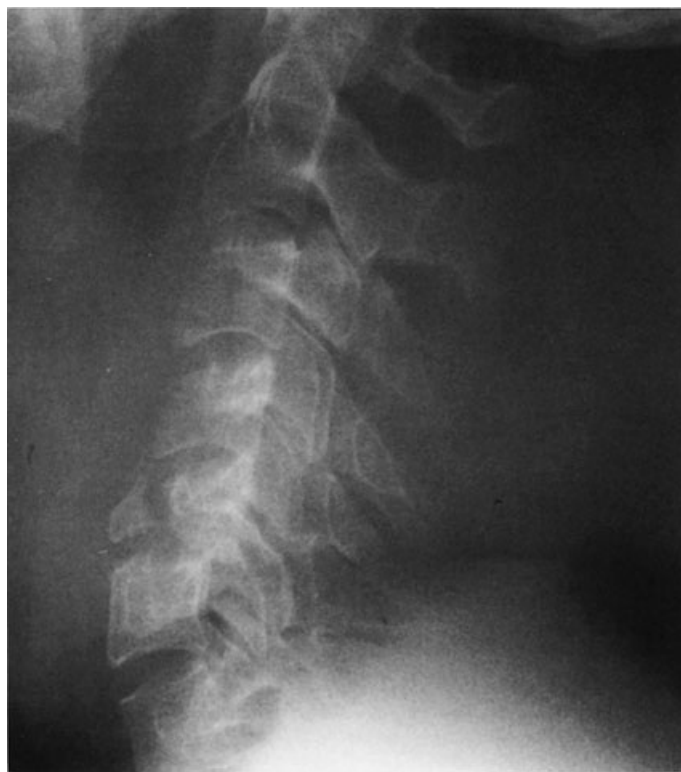

Figure 30-15 Fracture dislocation, C5 on C6. (From Lawrence PF. *Essentials of Surgical Specialties*. 3rd ed. Philadelphia, PA: Lippincott Williams & Wilkins; 2007.)

Acute fracture dislocations usually result from hyperflexion injuries or hyperflexion injuries with axial loading. When an axial load is involved, there is usually an associated compression or burst fracture of the vertebral body, and there may be associated fracture of the lamina. The flexion component often leads to disruption of the intraspinal ligament posteriorly and can lead to either unilateral or bilateral jumped facets

with anterior subluxation of the superior vertebral body in relation to the inferior vertebral body. Unilateral jumped facets can lead to a subluxation of up to a maximum of 25% vertebral body midsagittal width on lateral c-spine films. The A-P view is usually associated with misalignment of the spinous processes at this level because of the rotational component. Anterior subluxations >25% of the vertebral body midsagittal width on lateral c-spine films should lead one to suspect bilateral facet dislocation.

To rule out ventral herniated disc or hematoma with C3–C7 fracture dislocations, an MR scan is useful before the fracture is reduced. If there is no burst or compression fracture component likely to warrant intraoperative reduction through anterior corpectomy and cervical plate fusion, then an attempt at closed reduction may be made. After placing Gardner-Wells tongs percutaneously to purchase the skull bilaterally above the ear canal, weighted in-line traction is gradually initiated along with muscle relaxants. It is customary to start with 5 to 10 lbs of traction and then proceed in 5-lb increments waiting for a minimum of 20 to 30 minutes between each weight change and checking a lateral c-spine film prior to each new weight increment to assess for success of reduction or signs of overdistraction that might indicate ligamentous injury. Efforts continue until a maximum weight of 10 lbs per involved level is achieved, or until reduction is successful. Successful reduction gains should be held by halo immobilization for 3 to 6 months. Failure to achieve reduction usually leads to surgical exploration and intraoperative reduction and fusion. This can be done anteriorly with an anterior cervical discectomy with plate fixation after reduction or posteriorly with lateral mass plating fusion and/or intralaminar fusion sometimes supplemented by an intraspinous process dorsal tension band reconstitution, depending on the anatomy of the associated fractures. Facet fracture is a common reason for failure of closed reduction attempts. Very rarely, a C3–C7 three-column spinal fracture is so unstable as to require a 360° fusion both posteriorly and anteriorly.

Vertebral Artery with Cervical Fractures

Fractures involving the transverse foramen C2–C6 should raise the question of the status of the associated VA. Even cervical spine fracture not involving the transverse foramen can lead to VA occlusion or compromise caused by traumatic dissection. Although these injuries are rarely symptomatic because of the usual presence of a contralateral collateral VA, delayed embolization and posterior circulation stroke can occur. The VA should be examined for occlusion by means of CT angiogram, MR angiogram, or cerebral angiogram before considering a posterior-lateral fusion with screws. Both C2–T1 lateral mass and C1–C2 transarticular screw fixation run a small risk of VA injury. If the VA injured is the only remaining VA supplying the brainstem, then significant problems could result.

Thoracic Compression and Burst Fractures

Vertebral body compression fractures are the most common mid-thoracic traumatic fractures. Because of the presence of the circumferential rib cage at T1–T10, these fractures usually heal well without surgery and only require an external thoracolumbar sacral orthosis (TLSO) to assist with pain control. Standing weight-bearing T-spine films should then be obtained. Surgical intervention should be considered for ≥50% loss of body height and/or ≥20 degrees of kyphotic angulation, which are risk factors for progressive kyphotic angulation. Burst fractures are very rare in the T1–T10 thoracic spine, and operative indications include those for the compression fracture as well as ≥50% spinal canal midsagittal canal compromise on axial CT scan.

Thoracolumbar Junction Compression and Burst Fractures

The thoracolumbar junction (T11–L2) is a point of maximum axial load as well as a pivot point for thoracolumbar flexion. As a result, it is particularly prone to compression and burst fracture resulting from axial load coupled with flexion. Compression fractures do not disrupt the posterior wall of the vertebral body, whereas burst fractures include the posterior wall and often lead to retropulsion of bone fragments into the spinal canal. Surgical intervention should be considered for $\geq 50\%$ loss of body height and/or ≥ 20 degrees of kyphotic angulation, which are risk factors for progressive kyphotic angulation with either fracture type. An additional risk factor for progressive kyphotic angulation seen with burst fractures is $\geq 50\%$ midsagittal spinal canal compromise on axial CT scan. In the absence of these indications, additional surgical exploration considerations include three-column spinal disruption and canal compromise in a patient with an incomplete spinal cord injury. Surgical fusion can be done from the front with corpectomy and short-segment anterior-lateral plate; from the back with short-segment pedicle screw fixation with long-moment arm-chance screws utilized to maximize the chance of kyphotic correction, and anterior fragment reduction through ligamentotaxis (relying on the intactness of the posterior longitudinal ligament); from the back with long segment fixation (three levels above and three levels below the injury); or from a combination of anterior and posterior approaches.

Thoracolumbar Junction Chance Fractures

More common before the shoulder harness and airbags were added to the traditional lap belt in automobiles, the Chance fracture is the fracture that disobeys the three-column stability rule. It results from thoracolumbar hyperflexion and extension, leading to an axial plane fracture that goes through the pedicles and facet joints as well as either the vertebral body or the disc space. Paradoxically, these fractures are usually stable and can usually be treated with a TLSO brace for pain control followed by early mobilization. Surgical fusion can be considered if there is a need to explore the spinal canal for bone or disc fragment in the presence of a partial spinal cord injury, if the patient wishes to have more rapid active mobilization as part of a posttraumatic rehabilitation program, or if doubt remains about the fracture stability on the basis of anatomic concerns.

Lumbar-Sacral Fracture Dislocations

Lumbar-sacral fracture dislocations include traumatic L4–L5 or L5–S1 spondylolisthesis and combinations of vertebral body compression and burst fractures. These levels are below the level of the conus medullaris and thus do not risk spinal cord injury. The need for surgical fusion versus conservative management in a TLSO or lumbar-sacral corset is based on the same three-column injury anatomic criteria and progressive kyphosis risk criteria listed earlier. In addition, traumatic anterolisthesis $>25\%$ as well as lateral plane and rotational dislocations are given careful consideration. Surgical fusion can be performed posteriorly, anteriorly, or in a 360° combination.

Spinal Cord Injury Sequelae

Patients with spinal cord injuries are very susceptible to urinary reflux, urinary infection, decubitus ulcers of the skin, pneumonia, deep venous thrombosis, and pulmonary embolus. They are also at risk for septicemia from pyelonephritis, pneumonias, or infected decubitus. Autonomic dysreflexia can be a dangerous cardiovascular reflex response to overly rapid or aggressive bladder decompression.

Patients with spinal cord injury must begin mobilization soon after stabilization. A proper bowel regimen is critical, and both bowel training with daily suppositories and bladder training with intermittent catheterization begin as soon as spinal shock resolves. Compression stockings, sequential compression devices, and subcutaneous heparin are used as prophylaxis against deep venous thrombosis. Careful pulmonary toilet is maintained (usually with the assistance of a Roto-Rest bed in patients with high quadriplegia). Regular nursing positioning, skin care, and special antidecubitus beds are utilized. Physical therapists and occupational therapists begin working with the patient at the bedside, as soon as possible. Ultimately, early transfer to an inpatient spinal cord injury facility is ideal.

Degenerative Spine Disease

Degenerative diseases of the spine include disc herniation, spinal osteoarthritis and stenosis, and spondylolisthesis.

Disc Degeneration and Herniation

The intervertebral disc is composed of the nucleus pulposus and the surrounding annulus fibrosis. Degeneration of the disc occurs when the nucleus pulposus becomes desiccated because of age or recurrent trauma. This can be readily detected as a “black disc” on T2-weighted MR scan. In contrast, herniation of a disc occurs when the nucleus pulposus is extruded through a tear in the annulus. Extrusion usually occurs posterolaterally and often causes compression of a nerve root (radiculopathy). When it occurs centrally in the cervical or thoracic spinal canal, it can compress the spinal cord (myelopathy, anterior syndrome, lateral syndrome, or combination). Unlike disc herniation, disc degeneration is often asymptomatic.

Most symptomatic disc herniations occur in the lumbar or cervical regions. For the lumbar region, 95% occur at the L4–L5 and L5–S1 levels (point of maximal lumbar lordosis), with L3–L4 making up another 3% to 4%. Cervical disc herniation is also common, especially at the C5–C6 and C6–C7 levels (point of maximal cervical lordosis). C4–C5 and C7–T1 can also be affected. Symptomatic thoracic discs are uncommon, but may cause paraplegia. Bulging of a disc posteriorly beneath the posterior longitudinal ligament is often asymptomatic. Greater protrusion, with herniation and extrusion beneath or through the posterior longitudinal ligament, is likely to cause radicular pain and even neurologic deficit (Figure 30-16). Surgery for frank extrusion is more likely to relieve radicular pain than back or neck pain.

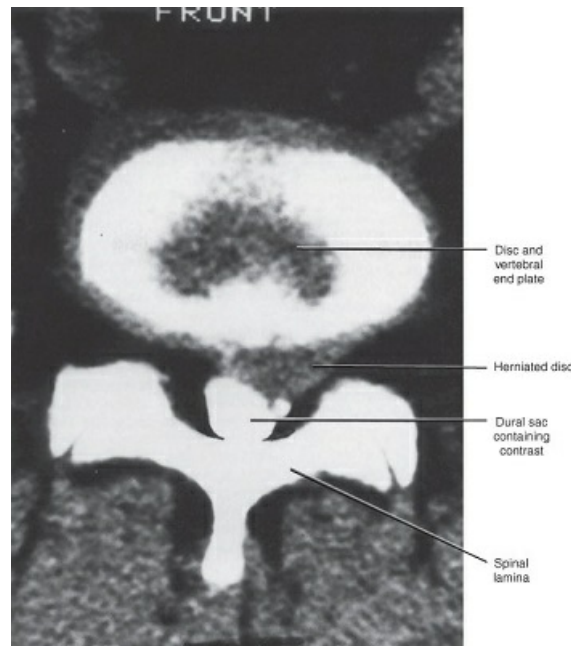

Figure 30-16 Positive contrast computed tomography showing a herniated nucleus pulposus at L5–S1. (From Lawrence PF. *Essentials of Surgical Specialties*. 3rd ed. Philadelphia, PA: Lippincott Williams & Wilkins; 2007.)

Symptoms of disc herniation almost always include pain, both in the spine and down one extremity. This pain is often exacerbated by straining, coughing, or sneezing, and by motion of the affected portion of the spine. Herniated discs and other cervical spine problems cause neck pain and often refer pain to the scapular region, arm, and hand. Lumbar disc herniations produce low back and leg pain that is usually worse on weight bearing. This leg pain is characteristically sciatic. It radiates down the posterior or lateral leg into the calf or even to the foot. Signs of disc herniation include radicular numbness and weakness within the innervation of a single nerve root as well as reflex loss (Table 30-5).

TABLE 30-5 Signs of Disc Herniation

Level	Root	Weakness	Reflex Loss	Numbness
C4–C5	C5	Deltoid	Biceps	Outer deltoid
C5–C6	C6	Brachioradialis	Brachioradialis	Thumb, index
C6–C7	C7	Triceps	Triceps	Middle
C7–T1	C8	Intrinsic hand	—	Pinky
L3–L4	L4	Tibialis anterior	Patella	Medial calf
L4–L5	L5	Extensor hallucis longus	—	Medial foot, 1st toe
L5–S1	S1	Gastrocnemius	Achilles	Lateral foot, left toe

Herniation of an L4–L5 disc usually compresses the L5 nerve root, although the L4 nerve root exits the spinal canal between the L4 and L5 vertebrae. Because the roots of the cauda equina leave the spinal foramina

just above the corresponding disc, they escape compression by herniations of the disc. The root that begins to leave the dural sac at this level to exit the foramen below is at risk from the usual lumbar disc herniation.

The differential diagnosis of cervical disc disease (neck or arm pain) includes angina if the patient has left arm pain, cervical osteoarthritis and stenosis, upper limb nerve entrapment, tumor or infection within or adjacent to the spine, and shoulder and elbow disease. Corresponding considerations in the lumbar region include vascular claudication, hernia, gynecologic disease, abdominal aortic aneurysm, spinal or retroperitoneal tumor or infection, lumbar osteoarthritis and stenosis, lower limb nerve entrapment, and hip and knee disease.

Initial treatment of most patients is conservative. The exception is patients who present with foot drop, bowel or bladder difficulties, or full-blown cauda equina syndrome or acute myelopathy. These patients should undergo urgent neuroimaging with consideration for early surgery if appropriate correlative abnormalities are identified. Initial conservative treatment consists of a short period of rest for the symptomatic spinal segment, analgesics, anti-inflammatory agents, and possibly muscle relaxants. In the cervical region, treatment includes a collar to limit motion and may include traction. In the lumbar region, treatment consists of at least 24 to 48 hours of rest, followed by a gradual increase of activity and progressive physical mobilization as tolerated. As improvement occurs, the patient may resume normal activities, but should avoid excessive lifting or bending. If progress is slow, physical therapy may be added to the regimen. Surgery is considered only if the patient shows no further progress over a period of weeks, if the condition worsens, or if there is marked weakness.

Disc herniation is suspected when examination and history localize the lesion to a specific nerve root. Diagnosis is confirmed by MR scan or myelo-CT scan. Back or neck pain with or without nonradicular arm or leg pain does not confirm that disc or foramen abnormalities seen on spine MR are the cause of the symptoms. Degenerative disc and spine abnormalities are seen in up to 70% of people in the United States over the age of 40. High confidence that the imaging abnormality is the source of the patient's symptoms requires clinical correlation to the correct affected nerve root.

Surgical treatment of disc herniation consists of microscopic or endoscopic excision. Percutaneous techniques are used, but their efficacy remains debatable and unproven. Standard techniques for lumbar or cervical discectomy include a posterior approach with limited removal of the adjacent lamina on the side of herniation, excision of the ligamentous flavum, gentle retraction of the nerve root, and removal of the underlying disc herniation. For cervical disc herniation, an anterior approach with or without spinal fusion with interposition bone graft and possible anterior cervical plate has become more common than posterior cervical discectomy. The disc is approached between the trachea and esophagus medially and at the carotid sheath laterally. The disc is excised through the anterior longitudinal ligament, back to and through the posterior longitudinal ligament. The herniated fragment is removed.

Good relief of radicular symptoms can be expected in >90% of patients with a clear radiculopathy that correlates with the lesion in question. Axial back and neck pain is less responsive with complete relief in only 60% to 70% of patients. Surgery is successful less often if these conditions are not met or if the patient has had a previous operation.

Foraminal Compression Syndrome

Even without frank disc herniation, radiculopathy can develop from foraminal or lateral recess stenosis because of a combination of three-dimensional factors. Disc bulge or herniation as well as endplate osteophyte

can compress from the front, whereas posterior compression from facet joint arthropathy compounds the situation from behind. Because of the common absence of frank disc herniation and the poor resolution of MR for bony anatomy, the extent of nerve root compression can be underestimated with isolated MR scanning. For this setting, plain CSF myelography with direct visualization of nerve root sleeve cutoff remains the most sensitive and specific test for confirming significant foraminal or lateral recess stenosis.

Treatment of this condition includes microscopic or endoscopic discectomy as described for disc herniation syndromes, but also critically depends upon decompressive microforaminotomy to deal with the facet overgrowth and osteophyte compression. Results are equally effective so long as bony decompression is judicious and does not lead to spinal instability.

Cervical Stenosis

Cervical spinal canal stenosis leads to signs and symptoms of myelopathy. In cases of multilevel disc degeneration with chronic osteophyte formation, multiple segmental spondylotic “bars” can cause compression from a ventral vector. Degenerative thickening of the posterior ligamentum flavum often associated with ligamental folding and buckling with extension can lead to compression from a posterior vector. Ultimately, canal stenosis can be caused by a combination of ventral and dorsal factors. Patients are more susceptible to developing cervical stenosis with myelopathy if they are born with a congenitally tight cervical canal to start with, as a result of short pedicles bilaterally. Asians are particularly prone to a special stenotic syndrome known as “ossification of the posterior longitudinal ligament (OPLL),” which causes the PLL to ossify (usually with the ventral dural incorporation into the bone formed).

Treatment of myelopathy from cervical stenosis involves enlargement of the cervical canal. For ventral vector spondylotic bar lesions, this can be done anteriorly with multilevel anterior discectomy and fusions or with vertebrectomy and strut graft instrumentation. Good results can be achieved with actual improvement in myelopathy in the majority of patients for segments extending up to three disc and two vertebral body lengths. Longer segments have a tendency to forfeit cervical lordosis and carry a higher incidence of graft and instrumentation failure. For posterior vector compression, a multilevel decompressive laminectomy with or without lateral mass fusion to prevent loss of cervical lordosis and subsequent swan-neck deformity can be done. Alternatively, a decompressive multilevel laminoplasty that reconstructs the posterior spinal canal with a larger diameter can be performed. Posterior decompressive operations can more easily be performed for disease affecting more than three motion segments (C2 or C3 to C7 can be completed in the same sitting). Posterior decompressions usually stabilize the patient’s clinical syndrome, but are less likely than anterior decompressions to actually reverse the process. Patients with OPLL are now more commonly treated with posterior decompressions because of the relatively high risk of disabling anterior dural tears and subsequent CSF leak seen with an anterior approach to this difficult disease.

Preexisting cervical spinal stenosis can predispose patients to developing an acute central cord syndrome from sudden flexion-extension movements. If this occurs, the patient is immobilized in a hard cervical collar while the swelling of the spinal cord is allowed to resolve. Surgical decompression is performed in a delayed fashion to avoid the risk of further irritating an already damaged spinal cord.

Lumbar Stenosis

Lumbar stenosis develops from a progressive encroachment of the spinal canal from the ventral aspect (disc

degeneration, disc bulge, and reactive osteophyte formation) as well as the two posterior-lateral directions (facet hypertrophy and arthropathy). These three compass points of encroachment can collectively so indent the dural sac that it comes to appear as a tricornered hat in cross-sectional diameter. The points of maximal compression are at the inferior level of each lamina, with interval widening between the rings of constriction. On lateral CSF myelogram, the thecal sac can come to look like a string of sausage links.

As the lumbar stenosis progresses, it puts pressure on the nerve roots at the level of the cauda equina. At rest they may be asymptomatic, but with exertion such as walking, there is no room for the nerve roots to swell with increased blood flow necessary to meet their increased metabolic demands. This supply-demand mismatch leads to nerve root dysfunction and radicular symptoms (radiating radicular pain, numbness and tingling paresthesias, and myotomal weakness), which can affect multiple nerve roots bilaterally, and to lower back pain. These symptoms characteristically come on with walking and are relieved by rest, especially if the patient rests flexed at the waist (leaning over or sitting down) in such a way as to increase the midsagittal spinal canal diameter to provide the nerve roots with more room. With time and progression, the patient reports being able to walk shorter and shorter distances before having to stop to rest. This classic syndrome is called “neurogenic claudication” and must be distinguished from vascular claudication because of peripheral vascular disease (see Chapter 26).

Diagnosis is easily made on MR scan or CSF myelogram/CT scan. Treatment consists of posterior decompression of the involved segments. Although simple multilevel decompressive laminectomy was the treatment of choice for many years, and usually led to dramatic immediate improvement, unintentional disruption of the large degenerated facet joints on one or both sides often led to subsequent need for lumbar fusion in approximately 10% of cases. A newer approach involves bilateral multilevel inferior hemilaminotomies with resection of the segmental ligamentum flavum as well as bilateral undercutting medial facetectomies and foraminotomies at each affected level. With the superior lamina at each level as well as the interspinous ligament preserved, it is hoped that this more involved procedure will lower the rates of secondary instability with multilevel wide decompressive laminectomy alone.

Spondylolysis and Spondylolisthesis

Forward slippage of one vertebral body on another (spondylolisthesis) most commonly occurs at the L4–L5 or L5–S1 level. Bilateral defects (spondylolysis) across the spinal lamina diagonally, just below the pedicle, allow the most rostrolateral part of each lamina, with the attached pedicle and vertebral body, to separate and shift anteriorly. The spinal canal is sometimes compromised. These shifts are most common in children and adolescents, and tend to stabilize. Back pain and nerve root compression symptoms can occur in this younger age group. Adults, especially older adults, sometimes have spondylolisthesis without spondylolysis. In these patients, ligamentous laxity that accompanies osteoarthritic change permits slippage of adjacent vertebral bodies on one another to cause stenosis of the spinal canal. CT and MRI scans are extremely helpful in evaluating the patient and planning surgery. Operative stabilization and fusion may be necessary. Decompression is performed if there is neurologic deficit or radicular pain. The nerve root involved is usually one above that usually encountered for degenerative disc disease (L4 for L4–L5, and L5 for L5–S1 spondylolisthesis).

Vascular Spine Disease

Spinal Cord AVM and Dural Arteriovenous Fistula

Spinal vascular malformations are uncommon, but are almost always AVMs, A-V dural fistulae, or cavernous malformations. Cavernous malformations occur within the cord, but AVMs may be located on the cord or within it. Dural A-V fistulae are always located adjacent to the spinal cord in intimate association with a segmental nerve root and its vascular pedicle. This relation to the cord defines the type and hazards of surgical treatment. Like tumors, lesions within the cord are more difficult to excise, and operation risks spinal paralysis to a far greater degree than operation on extramedullary AVMs. With dural A-V fistulae, the feeding arteries enter along the nerve root. Either surgical division of these feeders or, more recently, endovascular embolization of these feeders leads to cure. Vascular malformations of the cord often cause repeated attacks of spinal cord dysfunction or progressive spinal cord deficit. Spinal SAH is uncommon.

Spinal Cord Stroke

Stroke can affect the spinal cord from embolic occlusion of the anterior spinal artery or from border zone–flow-related ischemia because of significant systemic hypotension or loss of a major segmental feeding artery such as the artery of Adamkiewicz. The cord is most susceptible to flow-related ischemia at the T4–T5 level. The artery of Adamkiewicz is most susceptible to sacrifice during surgeries to repair abdominal aortic aneurysms, but can also be lost during left-sided retroperitoneal approaches to the thoracolumbar junction to repair and stabilize thoracolumbar compression or burst fracture. The syndrome is an anterior cord syndrome that spares the dorsal lemniscal pathways. Recent evidence suggests that lowering ICP by continuous perioperative lumbar drainage can lower the risk of anterior spinal artery infarction and reduce the severity of any subsequent stroke. It may be that this phenomenon works by optimizing spinal cord perfusion pressure by lowering ICP.

Epidural Hematoma

Spontaneous spinal epidural hematomas are associated with ruptured aneurysmal bone cysts involving the osseous spine, the rupture of dural A-V fistulae, and with iatrogenic coagulopathy. Iatrogenic epidural hematomas can be associated with LP, but are more commonly linked to the placement of epidural catheters for pain control and/or lower-extremity epidural anesthesia. In cases of abdominal aortic aneurysm repair performed under epidural anesthesia, neurosurgeons are often asked to distinguish catheter-related epidural hematoma from spinal cord infarction when the patient cannot move his or her legs postoperatively. The distinction is actually quite straightforward. Epidural hematomas lead to a posterior cord syndrome as opposed to the anterior syndrome seen with anterior spinal infarction. Even if the patient is intubated and sedated, somatosensory-evoked potentials will indicate whether dorsal lemniscal function is preserved. An MR scan should be able to distinguish a dorsal hematoma from edema within the substance of the spinal cord. Epidural hematomas are treated with urgent correction of any coagulopathy that may be present. If they are small and asymptomatic, they can be treated conservatively with observation. If they are symptomatic with cauda equina syndrome, conus medullaris syndrome, or any other cord compressive syndrome, they are surgically evacuated.

Spine Tumors

Spinal tumors are divided into three groups. These groups differ somewhat in age of presentation and prognosis. Extradural tumors arise from the osseous element of the spinal column (Figures 30-17 and 30-18). Intradural extramedullary tumors arise from the dural sheath around the spinal cord or from the Schwann cell sheath around the spinal roots. Intramedullary tumors arise from the glial element of the spinal cord or from trapped ectodermal elements. Presenting symptoms of spinal tumors can be a variation of any of the spinal cord syndromes described previously. Characteristically, they are also associated with back pain that is worse lying down, worse at night, and especially worse in the morning. A history of belt-like radiation of intercostal pain with Valsalva maneuver is also highly suggestive.

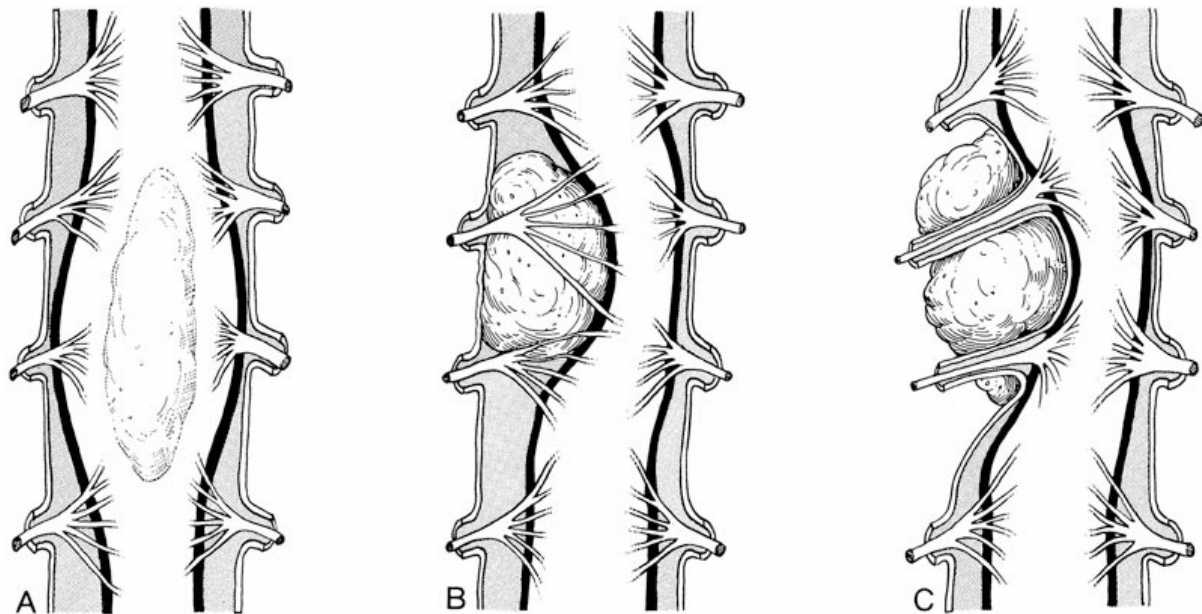

Figure 30-17 Spinal tumors. A, Intramedullary tumor causing bulging of the spinal cord. B, Extradural intradural tumor lying in the subarachnoid space, displacing and compressing the spinal cord, but not the dura. C, Extradural tumor lying in the epidural space, displacing the dural sac and the spinal cord. (From Lawrence PF. *Essentials of Surgical Specialties*. 3rd ed. Philadelphia, PA: Lippincott Williams & Wilkins; 2007.)



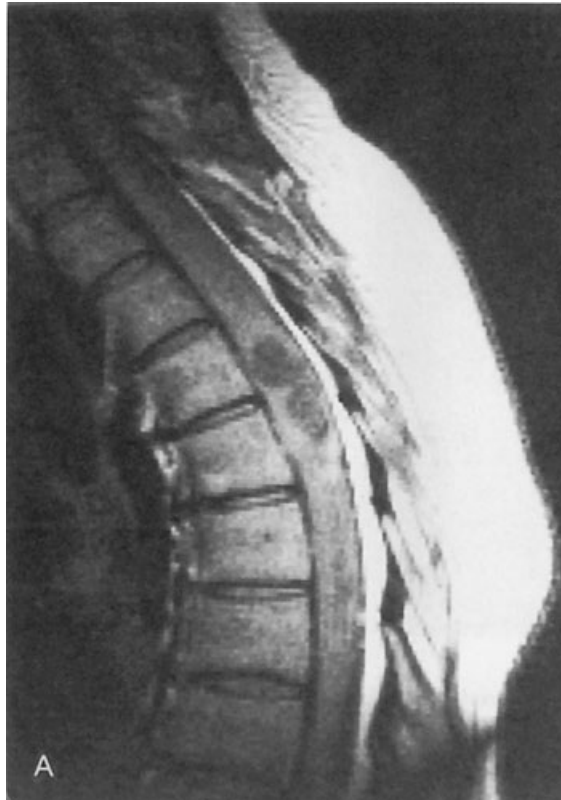

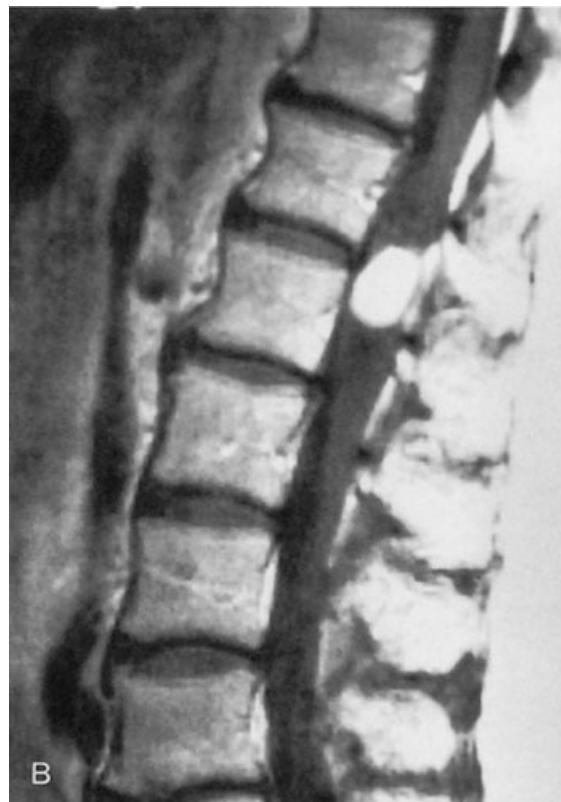

Figure 30-18 A, Enhanced magnetic resonance imaging showing spinal cord astrocytoma (intramedullary tumor). B, Enhanced magnetic resonance imaging showing spinal neurofibroma (extramedullary intradural tumor). (From Lawrence PF. *Essentials of Surgical Specialties*. 3rd ed. Philadelphia, PA: Lippincott Williams & Wilkins; 2007.)

Secondary (Metastatic) Extradural Tumors

The most common spinal tumors in adults are extradural and are usually metastatic (Figure 30-19). Metastases grow rapidly and usually cause symptoms of spinal cord compression that last from hours to a week. Most are carcinomas. Common primary lesions are located in the lung, breast, prostate, and kidneys. With the exception of lymphoma (which predominantly affects the dorsal and lateral epidural space), these tumors usually destroy the bone. They compress the spinal cord either by growing in the epidural space or by causing collapse of the involved vertebrae. This collapse causes distortion, narrowing, and instability of the spinal column. Radiologic evaluation starts with plain spine films. Extradural (metastatic) tumors destroy bony elements. X-rays may show vertebral collapse that spares the disc spaces, but not the cortical end plates. Often there is a loss of one or more pedicles (the winking owl sign—see Figure 30-19A). If plain x-rays appear normal but strong suspicion persists, a nucleotide bone scan can be very sensitive to subtle early lesions. Both CT myelography and MR scanning are used to evaluate these patients. MR scanning avoids the danger of LP and also visualizes the lesions, their effects on the spinal cord, and changes in the vertebrae. Gadolinium enhancement of MRI scan increases the definition of many spinal tumors. MRI scan is the most useful early step when a patient has spinal cord symptoms. It is especially urgent if the patient has a history of cancer.



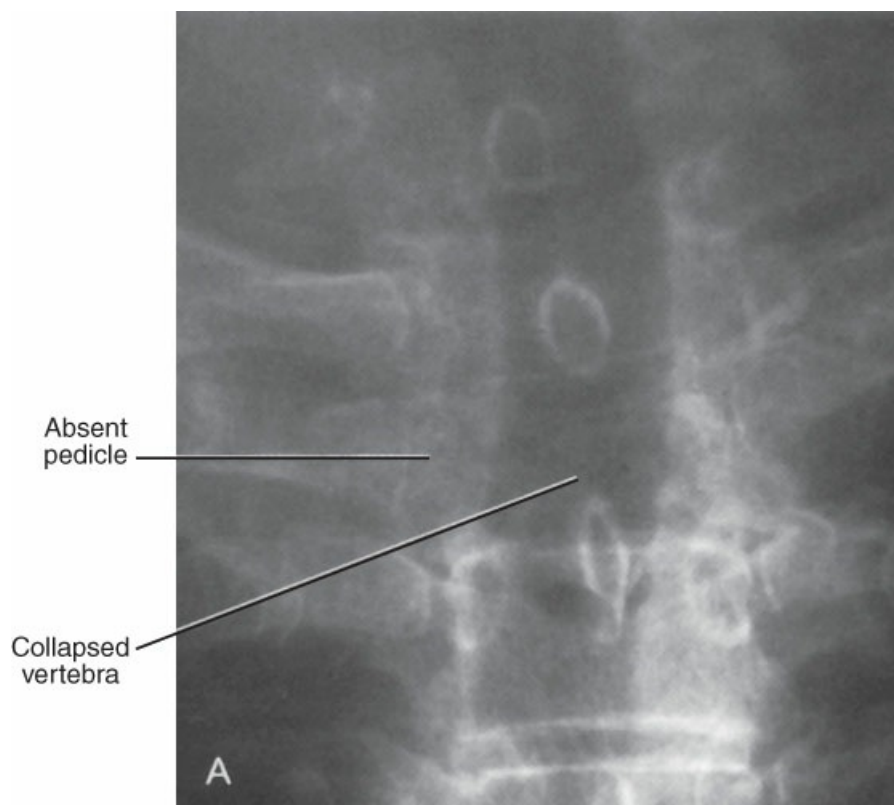

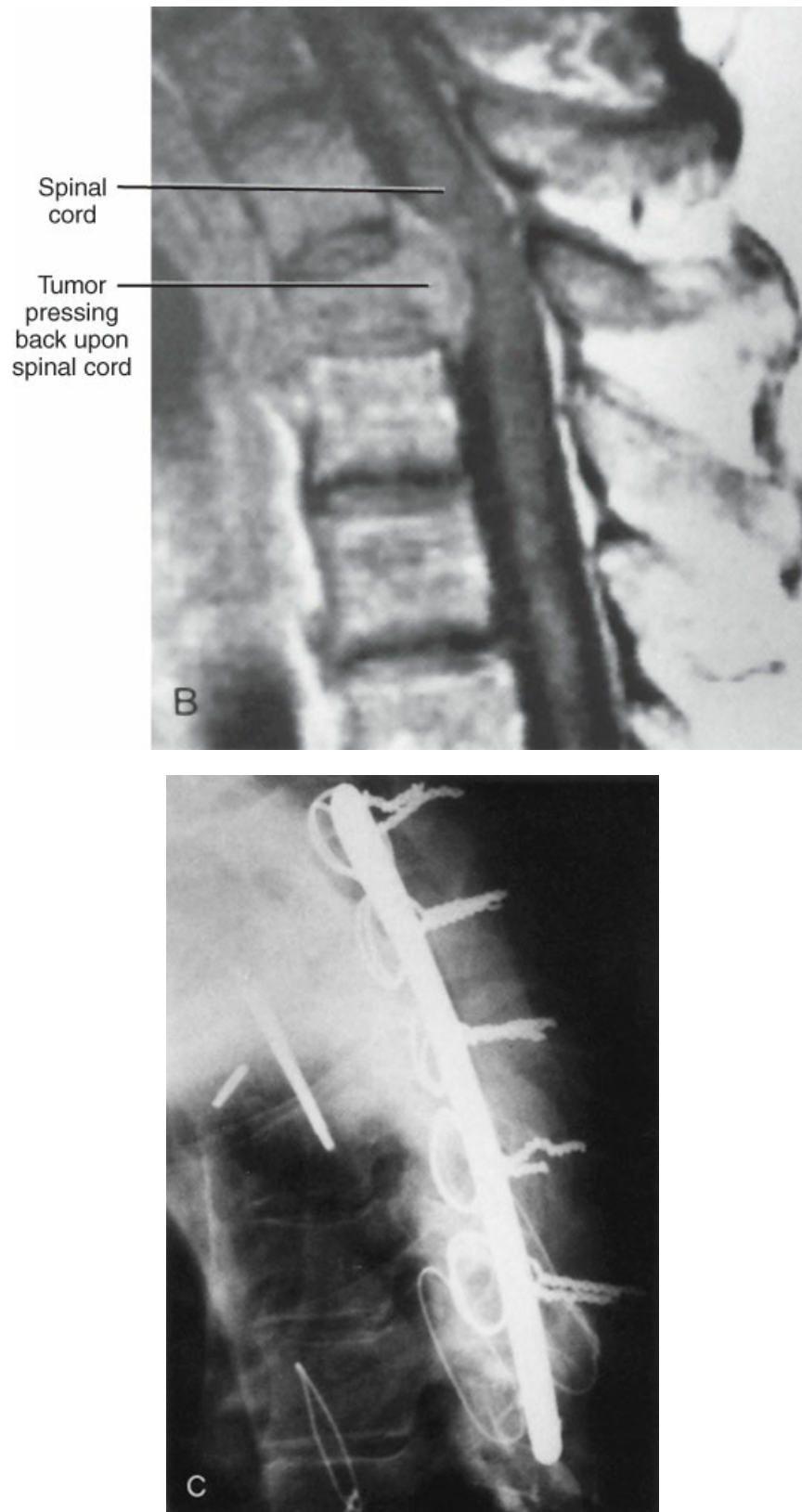

Figure 30-19 A, Metastatic tumor to the spine. B, Enhanced magnetic resonance imaging showing a metastatic spinal tumor. C, Lateral spine film after anterior decompression and fusion, with posterior stabilization and fusion, showing a metastatic spinal tumor. (From Lawrence PF. *Essentials of Surgical Specialties*. 3rd ed. Philadelphia, PA: Lippincott Williams & Wilkins; 2007.)

As soon as spinal cord compression from metastatic tumor is suspected, the patient is treated with high-dose intravenous steroids. If the patient is in good clinical shape and the tumor is radiosensitive, then emergent radiotherapy is begun and the patient observed closely for neurologic deterioration caused by tumor swelling in reaction to the radiation. In this setting, surgical decompression is reserved for evidence of neurologic deterioration. If the tumor is radioinsensitive, the patient is already on the verge of losing ambulatory function. If the imaging suggests significant kyphotic or pending kyphotic deformity, then decompressive surgery with or without fusion is performed, followed by postoperative radiotherapy. The location of the compression dictates the type of operation performed. If the compression is from the back of the spinal canal or in the lateral gutters, laminectomy with tumor removal from the extradural space should suffice. Fusion is seldom necessary. If the compression is from the front because of vertebral collapse with angulation or because of tumor anterior to the cord, the operation is more difficult. Although a lateral posterior (costotransversectomy or lateral extracavitary) approach is advocated, the most common approach is anterior decompression with subsequent fusion (see Figure 30-19C). Tumor surgery is most effective for patients who do not have a complete loss of spinal cord function. The ability of the patient to walk prior to surgery is the single most important determinant of whether the patient will be ambulatory after surgery. The average survival after surgery for metastatic disease is generally 6 months.

Primary Spine Tumors

Primary spine tumors include both intradural extramedullary tumors and intradural intramedullary tumors.

Intradural Extramedullary Spine Tumors

Intradural extramedullary tumors lie within the dural tube, but outside the confines of the spinal cord. In the cervical and thoracic spine, they lie adjacent to the spinal cord and the local nerve roots. They often distort and compress these structures and produce symptoms and signs of root or cord dysfunction. In the lumbar canal, they lie among the roots of the cauda equina and produce polyradicular symptoms and signs. These tumors are well circumscribed and do not extend over many segments. Because they are usually benign, the history is often long.

Neurofibromas are the most common intradural extramedullary tumors. They typically arise from a single dorsal sensory root. Multiple tumors are found in patients with neurofibromatosis. Neurofibromas can extend through an intervertebral foramen and grow out extradurally into the retropleural or retroperitoneal space. This dumbbell extension can become very large and may be the first portion of the tumor identified. For this reason, masses located near the spine require additional radiologic evaluation to determine whether they extend into the spinal canal.

Meningiomas are almost as common as neurofibromas and are based on the dura. They occur four times as often in women as in men. They are most common in the thoracic region and more commonly occur ventrally than dorsally.

The filum terminale within the cauda equina contains a continuation of the ependymal lining of the central spinal canal. It is prone to develop a particularly benign form of ependymoma known as a “myxopapillary ependymoma.”

Contrast-enhanced MR is the imaging procedure of choice for seeing the type and extent of the tumor as well as its relationship to the spinal cord. CT scanning is better able to assess the surrounding bone changes

resulting from the tumor. Neurofibromas may cause widening of a neural foramen on x-ray.

Intradural extramedullary tumors can be cured because they can usually be removed completely. Before the dura is opened, real-time ultrasound can be utilized to localize the tumor and ensure adequacy of rostral-caudal exposure. The operating microscope and microsurgical techniques, including the laser and ultrasonic aspirator, are used to remove the tumor. Laser is particularly effective and useful for dealing with lipomas. Neurologic function is monitored by a repetitive testing of somatosensory and motor-evoked responses. Lower-extremity and rectal electromyographic monitoring are useful for assisting with dissecting the cauda equina nerve roots free from a cauda equina schwannoma or myxopapillary ependymoma. A recurrence rate of only 6% after 15 years is reported for meningioma. Similar or better results are expected for neurofibroma. Of these patients, 80% improve and 50% become completely normal.

Intradural Intramedullary Spine Tumors

Intramedullary tumors lie within the substance of the spinal cord. They are more common in children than in adults. Some are associated with a large cyst and may be confused with simple syrinx. Astrocytoma of the spinal cord is the most common intramedullary tumor of childhood (see Figure 30-18A). The biologic behavior of this tumor resembles that of low-grade cerebral astrocytoma, including the common presence of a cleavage plane between low-grade tumor and spinal cord. Malignant forms are rare. In some regions, the tumors blend with the spinal cord and limit the extent of surgical excision.

Ependymoma of the spinal cord is the most common intramedullary tumor in adults. These tumors arise from the ependyma of the central canal. They are usually well demarcated, and gross total excision is feasible.

Hemangioblastomas of the spinal cord account for fewer than 10% of intramedullary tumors. These tumors are sometimes cystic, are fairly well circumscribed, and do not extend over many segments. Total removal is possible in most cases, although bleeding can be a problem. Just as with cerebellar hemangioblastomas, these tumors are often associated with von Hippel-Lindau syndrome and are often multiple.

Dermoids, epidermoids, and lipomas are also found within the spinal cord or cauda equina, usually at or below the conus. A dermoid is often associated with a dermal sinus tract in the skin overlying the spine. This tract leads to the intraspinal tumor. Likewise, a lipoma that involves the conus or filum is usually in continuity with an overlying subcutaneous extension. The skin overlying this region may contain a hairy patch or cutaneous hemangioma.

Contrast-enhanced MR is the imaging procedure of choice for delineating the type and extent of the tumor as well as its relationship to the spinal cord. CT scanning allows assessment of the surrounding bone changes resulting from the tumor. Intramedullary lesions can enlarge the spinal canal and increase the interpedicular distance.

Intramedullary tumors are treated surgically in an attempt to remove the tumor and prevent further neurologic deterioration. Unlike intracranial ependymomas, ependymomas of the spinal cord can often be removed completely. The lack of a clear cleavage plane between an anaplastic or malignant astrocytoma and the spinal cord hinders attempts at complete removal. Only approximately 50% of spinal astrocytomas can be removed relatively completely. Microsurgical techniques greatly facilitate resection. Even if gross total resection is not possible, spinal cord internal decompression as well as spacious dural patch grafting can

maximize additional functional time until deterioration restarts. Although most patients improve after surgery, spinal cord astrocytomas tend to recur, with increasing disability and even death. Radiation is an important adjunct in the management of chordoma. The role of radiotherapy in the treatment of intramedullary tumors (e.g., incompletely removed intramedullary astrocytomas) is poorly defined to date, but it is probably helpful for residual ependymomas.

Spine Infection

Spinal infections include discitis, osteomyelitis, and epidural abscess.

Osteomyelitis and Discitis

Discitis is far more common than osteomyelitis of the spine. It usually occurs in patients with diabetes, those who are immunocompromised, intravenous drug abusers, and patients with previous disc surgery. Infection is pyogenic (usually staphylococcal). Patients usually have severe back or neck pain and occasionally radicular pain. Local tenderness to both palpation and percussion is often present. Spinal cord or cauda equina compromise is rare. Within several months, spinal x-rays show dissolution of the vertebral end plates that define the disc space. Disc collapse and destruction follow. Ultimately, collapse and angulation of the adjacent vertebral bodies occur. MRI and CT scans show changes earlier than do x-rays. As with all types of spinal infection, the sedimentation rate is almost always elevated. Repeated studies provide a means to assess response to therapy. Fever and leukocytosis are uncommon because most cases are subacute or chronic and follow an indolent course.

Osteomyelitis can be bacterial, fungal, or tubercular in origin. Bacterial osteomyelitis often develops as a contiguous spread of an adjacent discitis. The most common fungal osteomyelitis is caused by coccidioidomycosis. Tuberculous osteomyelitis of the spine (Potts disease) is a chronic condition that usually begins beneath the two vertebral end plates that define a disc space and ultimately extends to involve both vertebral bodies. Unlike pyogenic osteomyelitis or discitis, in Potts disease, the disc architecture and endplates remain relatively well preserved. Collapse of the vertebral bodies can lead to angulation of the spine and kyphotic deformity. Infection may spread to form an epidural abscess. Angulation, epidural abscess, and even disc prolapse can compress the spinal cord and lead to paralysis. Associated paraspinal abscess is common and has a telltale radiographic appearance.

Discitis and osteomyelitis are treated with appropriate intravenous antibiotics for 6 to 8 weeks (which are best guided by culture results) and TLSO bracing to help control pain. Cultures can be obtained by CT-guided percutaneous needle biopsy, but can be sterile in up to 50% of postoperative discitis cases. Advanced osteomyelitis requires operative debridement and bone grafting. Tuberculous infection requires 12 to 18 months of multiple anti-TB agents. Coccidioidomycosis of the spine can be very difficult to clear, despite aggressive medical and surgical therapy.

Epidural Abscess

Epidural abscess may be caused by hematogenous spread or direct extension from an abscess of the vertebral body, disc, or paraspinal tissues. These abscesses are usually pyogenic (mostly staphylococcal) and often occur in the thorax. Acute abscesses cause neck or back pain, fever, and spinal tenderness. Progression is similar to

that of epidural tumors, with subsequent onset of radicular pain followed by spinal cord paralysis. Chronic abscesses progress more slowly and usually do not cause fever or leukocytosis. MRI scan is especially helpful in identifying the lesion. Treatment requires appropriate antibiotics and surgical drainage.

PAIN

The best strategy for treating most pain involves determining and removing its cause. Unfortunately, this is not always possible. Some causes of pain cannot be removed. In addition, there are situations and conditions where the upstream pain circuitry either becomes hypersensitive to even minor or trivial stimulation (e.g., dysesthesia, causalgia, reflex sympathetic dystrophy) or becomes autonomous at a CNS level, with pain occurring even in the absence of stimulus (e.g., anesthesia dolorosa or phantom limb pain). Cancer pain in terminally ill patients remains a major problem in our health system. Although pain medications are the first line of defense for palliation in these situations, they do not always work (particularly for autonomous central pain), and patients can become refractory to relief even at supratherapeutic doses. Some chronic pain medications also come with unwanted end organ (liver or kidney) side effects as well as physical and psychosocial dependence issues. When these situations are recognized, neurosurgeons can be of assistance. The best treatment for a given condition often varies with the specific requirements of the case and the surgeon's judgment. The issues can be complex and are not always straightforward or clearly defined. Attempting to treat a chronic pain syndrome from a purely organic or physical standpoint is not likely to work or lead to a durable response, unless the psychosocial issues intimately related to the syndrome are also addressed simultaneously.

Specifically Treatable Syndromes

There are specific pain syndromes, usually related to the cranial nerves, that have a long history of successful treatment with neurosurgical procedures. With these syndromes, correct recognition and diagnosis of the syndrome and early referral to the neurosurgeon will often lead to the best outcome for affected patients.

Trigeminal Neuralgia

Trigeminal neuralgia is a facial pain syndrome that affects the distribution of the trigeminal nerve (cranial nerve V). It is usually unilateral, but in rare situations (2% to 4%) can be bilateral. It is characterized by sudden shock or sharp-stabbing episodes of pain radiating down one or more trigeminal divisions. Early in the syndrome the pain tends to last only seconds before ending just as abruptly as it started. Later in the syndrome painful shocks can temporally group or cluster in a string of repetitive tetanic jolts that may make the pain seem like it lasts for a few minutes before it resolves. Early in the syndrome the patient experiences no pain or other trigeminal symptoms between episodes. The pain comes spontaneously in an unpredictable manner, but also can be triggered by trigeminal tactile stimulation (e.g., cold wind on the face, brushing teeth, washing face, putting on makeup, talking, or even chewing). Through operant conditioning, the patient soon learns which activities to avoid. Neurologic examination is usually grossly normal, but very careful testing reveals subtle hypalgesia (10% to 20%) in the medial distribution of V2 or V3 in up to one-third of patients. This incidence increases with chronicity of the syndrome and with surgical attempts at treatment. Spontaneous periods of remission lasting up to 6 months in length are common (up to 50% of patients), but recurrence is

the rule, because the syndrome is slowly progressive in severity, frequency, and trigeminal nerve distribution. The pain of trigeminal neuralgia is so excruciating that patients will abruptly stop whatever they are doing and hold themselves immobile until it passes. Before the development of neurosurgical interventions, it was probably second only to cancer as the most common medical condition leading to patient suicide.

Differential diagnosis includes temporal-mandibular joint syndrome, postherpetic neuralgia, cluster headache, and deafferentation facial pain. Approximately 98% of cases are considered idiopathic in origin, with vascular cross-compression of the nerve affecting myelin insulation at the nerve root entry zone considered to be the likely cause. The remaining 2% of patients include patients with multiple sclerosis (~2% of multiple sclerosis patients will develop trigeminal neuralgia), brainstem lacunar infarctions in the trigeminal system, or cerebellopontine or Meckel's cave mass lesions (e.g., tumors, cysts, aneurysms, or AVMs). MR scanning is useful to rule out these alternate causes. It does not, however, rule in or out vascular compression, given the size and multiplicity of vessels found to be involved at surgical exploration.

Initial therapy involves anticonvulsant medications to raise the threshold for electrical stimulation of the trigeminal system. Carbamazepine and oxcarbazepine have been proven to be the most effective agents in clinical trials and appear to be equivalent in terms of short-term efficacy. Oxcarbazepine is currently preferred because of a more favorable toxicity and side-effect profile, but lacks the long-term follow-up data available for carbamazepine. Approximately 95% of trigeminal neuralgia patients will respond to initial anticonvulsant therapy. Unfortunately, some are intolerant of side effects, some have idiosyncratic drug reactions, and some tend to gradually become refractory to increasing doses as the syndrome progresses. Approximately 56% of patients will fail carbamazepine therapy for one of these reasons over a period of 16 years. Despite these observations, it remains a sad truth that most trigeminal neuralgia patients will have undergone several dental procedures over a period of several years before the correct diagnosis is made, and the average trigeminal neuralgia patient has suffered with the syndrome for >5 years and has seen two to four neurologists before he or she is finally referred to a neurosurgeon.

In well-trained and experienced hands, microvascular decompression of the trigeminal nerve leads to initial cure (no pain, no medications) in approximately 80% of patients, and this success remains durable at 70% up to 20 years. Other important palliative treatment options include procedures that selectively and partially damage the ganglion or nerve root with either heat (percutaneous radiofrequency lesion), chemicals (percutaneous glycerol rhizotomy), mechanical crush (percutaneous balloon compression), or highly concentrated radiation (gamma knife stereotactic radiosurgery). The latter four procedures do not address the purported cause of the syndrome and are designed to treat the symptom. As palliative procedures they are all initially effective in about 65% to 80% of cases (pain-free with or without medications at 1 year). However, they each have an annual recurrence rate of approximately 6% to 10% per year, so that by 5 years after treatment, this number drops to approximately 50%. The need for repeat palliative intervention is common. Currently, stereotactic radiosurgery appears to have the lowest rate of treatment-related numbness, and it avoids percutaneous needle placement from the cheek into the foramen ovale. Unfortunately, it is not immediately effective, with lesion maturation and therapeutic effect usually requiring 6 to 8 weeks (range, days to 6 months).

SUGGESTED READINGS

Jüttler E, Unterberg A, Woitzik J, et al; DESTINY II Investigators. Hemicraniectomy in older patients with extensive middle-cerebral-artery stroke. *New Engl J Med*. 2014;370(12):1091–1100.

Lawton MT, Vates GE. Subarachnoid hemorrhage. *New Engl J Med*. 2017;377(3):257–266.

Sanai N, Mirzadeh Z, Berger MS. Functional outcome after language mapping for glioma resection. *New Engl J Med*. 2008;358(1):18–27.

Sample Questions

Questions

Choose the best answer for each question.

1. What percentage of stroke volume (from each heartbeat) does the brain receive?
 - A. 5%
 - B. 20%
 - C. 40%
 - D. 60%
 - E. 80%

2. What is the first step in evaluating a patient with an acute head injury?
 - A. CT scan
 - B. Neurologic examination
 - C. ABCs (airway, breathing, and circulation)
 - D. GCS score
 - E. MRI scan

3. Which of the following is correct?
 - A. Intravenous TPA cannot be given within 3 hours of the stroke onset.
 - B. The maximum therapeutic window for TPA is usually 3 to 6 hours after ictus for ICA emboli or thrombosis.
 - C. TPA should be given only after 12 hours after the stroke onset.
 - D. TPA can be given up to 36 hours after infarction onset in the case of posterior circulation vertebrobasilar disease.
 - E. TPA must be given for all TIAs.

4. A 27-year-old male is brought to the emergency department after surviving a motor vehicle accident where he fell and hit his head on the ground. A CT scan is taken and shows a fracture of the temporal bone and a lenticular hematoma. Which of the following is the most likely differential diagnosis?
 - A. Subdural hematoma
 - B. Epidural hematoma
 - C. Subarachnoid hemorrhage

- D. Intraparenchymal hematoma
 - E. Stroke
5. Which is the most common cancer to metastasize to the CNS?
- A. Lung cancer
 - B. Prostate cancer
 - C. Ewing's sarcoma of the bone
 - D. Renal cell carcinoma
 - E. Glioma

Answers and Explanations

1. Answer: B

Twenty percent of blood flow is given to the brain, demonstrating its flow importance. Except for the heart, the first area of perfusion is also the brain. For more information on this topic, please see the section on Blood Supply.

2. Answer: C

Even before neurologic examination and CT scans of a trauma scenario, it is important that the ABCs are evaluated and treated first in a head injury scenario. For more information on this topic, please see the section on Evaluation of Acute Injuries.

3. Answer: B

TPA can be given within the first 6 hours after an ischemic infarct in an attempt to reperfuse the brain. There are current trials to aim to extend this treatment window, but currently less than 6 hours is standard. That is why neurologic assessment and evaluation is of critical and time importance. For more information on this topic, please see the section on Ischemic Infarction.

4. Answer: B

A temporal bone fracture is most commonly associated with a laceration of the MMA, which results in an epidural hematoma. Epidural hematomas are surgical emergencies. For more information on this topic, please see section on Epidural Hematomas.

5. Answer: A

The most common metastasis to the brain from other organs are lung, breast, skin, gastrointestinal, and kidney cancers. Because lung cancer is the most common of those, it is also the most common brain metastasis. For more information on this topic, please see the section on Secondary (Metastatic) Brain Tumors.

Index

Note: Page numbers followed by “*f*” denote figures and “*t*” denote tables.

A

AAA. *See* Abdominal aortic aneurysm (AAA)

Abdomen

- acute, 410
- examination, trauma in pregnancy, 104–105
- plain radiographs of, 250

Abdominal aortic aneurysm (AAA)

- complications of repair, 518–519
- endovascular repair of, 517
- localization and incidence of, 515*t*
- repair of, 518*f*
- treatment for, 516–518, 517–519, 517–519*f*

Abdominal cavity, 96, 97*f*

Abdominal compartment syndrome (ACS), 61, 101

Abdominal hernias, 126

Abdominal injuries

- adjunctive diagnostic tools, 97, 97–98*f*
- anatomic considerations of, 96
- in children, 420–421, 421*f*
- initial evaluation of, 96–97, 97*f*
- operative care, 97–98

Abdominal “seatbelt sign,” 100

Abdominal wall

- defects, 127. *See also* Omphalocele; Gastroschisis
- hernias, 129
 - abdominal wall layers, 125
 - anatomy of, 125
 - clinical presentation of, 127–128
 - component separation repair, 129
 - hernia-specific factors, 128
 - of inguinal region, 135*f*
 - mesh repair, 128–129
 - minimally invasive *vs.* open approach for, 129, 130*f*

- modifiable risk factors, 128
 - myopectineal orifice (groin) hernias. *See* Myopectineal orifice (MPO), hernias
 - obturator, 137
 - possible sites of, 125*f*
 - seroma, 130
 - types, 125–127, 125–127*f*
- musculature, 129
- reconstruction of, 471–472
- Abdominoplasty, 474, 474*f*
- ABI (ankle-brachial index), 103–104
- Abrasions, 431
- Abscess. *See specific abscesses*
- Acarbose, 183*t*
- ACC (adrenal cortical carcinoma), 306, 307–308
- Accelerated acute rejection, after transplantation, 350
- Acellular dermal matrix (ADM), 433
- Acetaminophen, 121, 392, 392*t*
- Achalasia, 158–160, 159
 - treatment of, 159, 160*f*
- Achilles tendon rupture, 608–609
- Acid–base balance, 20–21
- Acoustic neuroma, 697*f*
- Acquired autoimmune hemolytic anemias, 338
- Acquired deformities
 - abdominal wall reconstruction, 471–472
 - head and neck reconstruction, 472, 473*f*
 - lower extremity reconstruction, 470–471
 - perineal reconstruction, 472
 - postmastectomy breast reconstruction, 469–470, 470*f*
 - pressure sore reconstruction, 471, 472*f*
- Acral lentiginous melanoma, 376
- Acromioclavicular (shoulder) separation, 607
- ACTH (adrenocorticotrophic hormone), 697
- Actinic keratosis, 438
- Acute colonic pseudo-obstruction (ACPO), 230
- Acute hematogenous osteomyelitis
 - clinical presentation of, 616
 - evaluation and treatment for, 616–617
 - pathology of, 616
- Acute kidney injury (AKI), 2, 59

- access for dialysis, 61*f*
- management of, 60
- renal monitoring, 59–60
- renal replacement therapy (RRT), 60
- staging of, 60*t*
- Acute mesenteric ischemia (AMI), 529
 - clinical presentation of, 205
 - complications, 206
 - diagnosis of, 205
 - pathophysiology of, 204–205
 - treatment for, 205–206
- Acute otitis media (AOM), 558
- Acute rejection, after transplantation, 350
- Acute respiratory distress syndrome (ARDS), 263
- Acute surgical wound failure. *See* Dehiscence
- Acute traumatic coagulopathy (ATC), 40
- Acute tubular necrosis (ATN), 2
- Addisonian crisis, 309
- Adenocarcinoma, 151, 207
 - prevalence of, 151
- Adjustable gastric banding (AGB), 187, 187*f*, 190*f*
 - complications, 189–190
- ADM (acellular dermal matrix), 433
- Adrenal adenoma, 306
- Adrenal cortex, 304–306, 305*t*
- Adrenal cortical carcinoma (ACC), 306, 307–308
- Adrenal crisis, 52
- Adrenal glands. *See also specific diseases*
 - anatomy of, 304, 304*f*
 - physiology of, 304–306, 305*t*
- Adrenal insufficiency
 - perioperative management of patient with, 5
 - stress steroid coverage, 5*t*
- Adrenal insufficiency of critical illness (AICI), 62
- Adrenal mass, incidentally discovered, 308
- Adrenocorticotrophic hormone (ACTH), 697
- Adson's test, 544
- Adult respiratory distress syndrome (ARDS), 57
- Adventitia (paraesophageal tissue), 141, 512
- Aerodigestive tract injury, 103

Aesthetic surgery

- aging face surgery, 474
 - blepharoplasty, 475, 475*f*
 - botulinum toxin, 476
 - chemical peels, 476
 - facelift, 475, 475*f*
 - laser-assisted skin resurfacing, 475
 - rhinoplasty, 475–476, 476*f*
 - soft tissue fillers, 476–477
- body-contouring surgery
 - abdominoplasty, 474, 474*f*
 - breast surgery, 472–474, 473*f*
 - suction-assisted lipectomy, 474

Afferent loop obstruction, 181

AFP (α -fetoprotein), 670

Age-specific hypotension, 105

Aggressive fibromatosis (desmoid), 383–384, 384*f*

Aging face surgery, 474

- blepharoplasty, 475, 475*f*
- botulinum toxin, 476
- chemical peels, 476
- facelift, 475, 475*f*
- laser-assisted skin resurfacing, 475
- rhinoplasty, 475–476, 476*f*
- soft tissue fillers, 476–477

Airway

- assessment, 87, 88*f*
 - for burn patient, 112
 - of injured child, 420
 - in pediatrics, 105

AJCC (American Joint Committee on Cancer), 367

AKI. *See* Acute kidney injury (AKI)

Alcohol withdrawal syndrome, 63

Alcoholic liver disease, 332

Aldosterone, 305, 305*t*

Aldosterone-to-renin ratio (ARR), 307

Alemtuzumab (Campath), 351*t*, 353

Alkaline phosphatase (ALP), 244

Alkaline products, 162–163

Alkaline reflux gastritis, 181–182

Allen's test, 459
 Allergen immunotherapy, 564
 Allergic rhinitis, 564
 Alloderm, 433
 Allograft, 348, 433
 AlloMax, 433
 ALP (alkaline phosphatase), 244
 α -fetoprotein (AFP), 670
 Amastia, 278
 Amaurosis fugax, 531
 Amazia, 278
 Amebic abscess, 323–324
 American Academy of Pediatrics (AAP), 558
 American Joint Committee on Cancer (AJCC), 367
 American Joint Committee on Cancer, 152
 American Urological Association symptom score test, 637
 Aminoglutethimide, 306
 Amitriptyline, 655
 Ampicillin-sulbactam, 79^t
 Amputations, 463
 Amyloid angiopathy, 691
 Anal canal. *See also* Anorectal abscess; Anorectal malformations
 normal anatomy of, 218^f
 Anal fissures, 238–239
 Analgesia, 121^t
 Anaphylactic shock, 52
 Anaplastic carcinoma, 299
 Anastomotic leak, 188
 Anastrozole, 289
 Anatomic snuff box, 457
 Androgen, 305^t
 Aneurysmal subarachnoid hemorrhage, 691–693, 692^f
 Aneurysms, 497, 498^f, 514–515. *See also specific aneurysms*
 classification of, 515^f
 clinical presentation of, 515–516
 computed tomography of, 517^f
 etiology of, 516^t
 of subclavian artery, 544, 545^f
 Angiomyolipoma, 645
 Angular limb deformities, 611

- Animal bite, 431
- Ankle
 - fractures, 599*f*
 - injuries, 598–599, 599*f*
 - sprains, 604, 604*f*
- Ankle-brachial index (ABI), 103–104
- Annular pancreas, 258
- Annulus fibrosus, 622
- Anorchia, 669
- Anorectal abscess, 237
 - presentation and evaluation of, 237
 - treatment of, 237
- Anorectal malformations
 - clinical presentation and evaluation of, 400, 401*f*
 - pathophysiology of, 399–400, 400*f*
 - prognosis for, 401
 - treatment for, 400–401
- Anotia, 469
- Antecubital fossa, open wound of, 437*f*
- Anterior approach, 133
- Anterior drawer test, 606
- Anterior mediastinum, 503
- Anterior spinal cord syndrome, 704–705
- Antibiotics
 - for appendicitis, 411
 - for contaminated wounds, 431
 - empiric, for ventilator-associated pneumonia, 79
 - for necrotizing enterocolitis, 402
 - for osteomyelitis and discitis, 716
 - perioperative, for surgical infection, 76–77, 76–77*t*
 - prophylaxis
 - for bacterial endocarditis, 492–493, 493*t*
 - for mandibular fractures, 443
 - for prostatitis, 636
 - for short-bowel syndrome, 403
- Antibody crossmatch, after transplantation, 350
- Anticoagulation therapy
 - for acute arterial occlusion, 531
 - for cerebrovascular disease, 533
 - for deep vein thrombosis, 538

- for pulmonary embolism, 539
- Antilymphocyte globulin (ATGAM), 352
- Antiplatelet therapies, for cerebrovascular disease, 533
- Antithyroid drugs, for Graves' disease, 297
- Antrectomy, 177*f*
- Anus and rectum
 - anal fissures, 238–239
 - anatomy of, 219
 - anorectal abscess
 - presentation and evaluation of, 237
 - treatment of, 237
 - anoscope, 220*f*
 - blood supply of, 217*f*
 - evaluation, 220–221
 - fistulae-in-ano, 238
 - hemorrhoids, 236
 - clinical presentation and evaluation of, 236
 - treatment of, 236–237
 - presentation and evaluation of anorectal pathology, 235
 - rectal prolapse (procidentia), 235
 - clinical presentation and evaluation of, 236
 - treatment of, 236
 - sexually transmitted diseases
 - bacterial infections of, 239
 - viral infections of, 239–240
- Anxiety, 121
- AOM (acute otitis media), 558
- Aortic dissection, 494, 520
 - anatomy and classification of, 495–496, 496*f*
 - clinical presentation and evaluation of, 496, 497*f*
 - pathophysiology of, 495
 - treatment for, 496–497, 497*f*
- Aortic graft infection, 519
- Aortic regurgitation, 490
- Aortic valve disease, 490, 491*f*
- Aortitis, 493
 - giant cell arteritis, 494
 - takayasu arteritis, 494
- Aortobifemoral bypass graft, 525–526, 526*f*
- Aortoenteric fistula, 519

- Apligraf, 433
- Appendectomy, 213
- Appendiceal adenocarcinoma, 214
- Appendiceal tumors, 213–214
- Appendicitis, 210, 410
 - acute, 83
 - anatomy of, 211
 - clinical presentation and evaluation, 211–212
 - complications, 213
 - differential diagnosis, 212–213
 - pathophysiology, 211
 - significance and incidence, 211
 - symptoms of, 214
 - treatment, 213
 - appendiceal tumors, 213–214
 - clinical presentation and evaluation of, 411, 411^f
 - complications of, 411
 - incidental appendectomy, 213
 - nonoperative management of, 213
 - treatment for, 411
- Appetite regulation, 183
- ARC (arcuate nucleus), 183^f
- ARR (aldosterone-to-renin ratio), 307
- Arterial blood supply
 - celiac axis, 258, 260
 - superior mesenteric artery, 258–260
- Arterial bypass graft procedures, 526
- Arterial disease
 - acute arterial occlusion
 - clinical manifestations and diagnosis, 529–530, 529^f
 - treatment for, 530
 - anatomy of, 512, 513^f
 - aneurysms, 514–515
 - aortic aneurysms, treatment for, 516–518, 517–519, 517–519^f
 - classification of, 515^f
 - clinical presentation of, 515–516
 - complications of repair, 518–519
 - computed tomography of, 517^f
 - etiology, 516^t

- localization and incidence of, 515^t
 - peripheral aneurysms, 519–520
- aortic dissection, 520
- atherosclerosis, 512–514, 513–514^f
- cerebrovascular insufficiency, 530–531, 531^f
 - clinical presentation of, 531–533, 532–533^f
 - treatment for, 533–534
- chronic intestinal ischemia, 527^f
 - clinical manifestations and diagnosis of, 527
 - treatment for, 527–528
- peripheral arterial occlusive disease
 - clinical presentation of, 521–522
 - diagnostic imaging in vascular disorders, 523, 523^f
 - endovascular therapy for, 523–525, 524^f
 - evaluation of, 522–523, 522^f
 - medical management of, 523
 - physiology of, 520–521, 521^f
 - surgical management of, 526^f, 526–527, 526^t
- renovascular hypertension, 529^f
 - diagnosis of, 528–529
 - treatment for, 529
- vertebral basilar disease, 534, 534^f

Arterial occlusion, 512–514

- acute
 - clinical manifestations and diagnosis, 529–530, 529^f
 - treatment for, 530

Arterial stenosis, 512–514

Arteriography, 532

Arteriovenous fistulae, 543

- congenital, 416

Arteriovenous malformations (AVMs), 543, 691, 691^f

Artery of Adamkiewicz, 704

Arthritis, hand, 466. *See also specific arthritis*

Arthrosis, 620

Artificial dermis, 117

Ascites, 330–331

Aspartate aminotransferase (AST), 244

Aspiration, of foreign body in children, 422–423, 423^f

Aspiration pneumonia, 501

- Aspirin, 40, 54, 169, 488, 533
- Assist control (AC), 56
- AST (aspartate aminotransferase), 244
- Astrocytoma, 695–696, 715
- Astrointestinal stromal tumors, 174
- Asymptomatic gallstones, 246
- Asymptomatic hernias, 127
- Asystole, 59
- ATC (acute traumatic coagulopathy), 40
- Atelectasis, 9–10
 - management of postoperative, 10
- Atherectomy, 524, 524^f
- Atherosclerosis, 493
 - aneurysms with, 515
 - carotid bifurcation, Glass model of, 514^f
 - risk factors for, 512, 514^f
 - sequelae of, 513–514
 - signs of, 512
 - time course of, 513^f
- Atherosclerotic cardiovascular disease, 484
- Atherosclerotic plaque, enlargement of, 520, 521^f
- Atherosclerotic renal artery lesions, 528
- ATN (acute tubular necrosis), 2
- Atresia
 - colon obstruction by, 398
 - duodenal obstruction by, 396
 - small intestinal obstruction by, 397, 399^f
- Auditory brain stem response test, 554
- Auerbach's plexuses, 217
- Augmentation mammoplasty, 472
- Augmented virtual reality, 121
- Auricular hematoma, 556
- Autograft, 117, 348, 433, 491–492
- Autonomic neurogenic bladder, 658
- Avascular necrosis, 594
- Avulsions, 431
- Axilla, assessment of, 288
- Axillary sheath, 277
- Azathioprine (Imuran), 351^t, 352

Azoospermia, 672

B

B cells, 349

Babinski reflex, 682

Babinski sign, 90, 626

Bacillus Calmette-Guérin (BCG), 659

Bacterial cystitis, 654, 655*t*

Bacterial endocarditis, 492–493, 493*t*

Bacterial osteomyelitis, 715

Bacterial rhinitis, 564

Bacteroides fragilis, 219

BAI. *See* Blunt aortic injury (BAI)

BAL (bronchoalveolar lavage), 65

Balanitis xerotica obliterans (BXO), 660, 661*t*

Band erosion, 190

Bariatric operations, 185, 186*f*

- benefits of, 191

- complications of, 187–188, 187*t*

 - abdominal x-ray of biliopancreatic limb obstruction, 189*f*

 - adjustable gastric band complications, 189–190

 - anastomotic leak, 188

 - biliopancreatic limb obstruction, 189

 - cholelithiasis, 189

 - internal hernia, 189

 - marginal ulcer, 188

 - nutritional disturbances, 188

 - postoperative bleeding, 188

 - stricture, 188

 - useful medications related, 190*t*

Barium, 144

- enema, 212, 220, 233*f*

- esophagography, 144

Barotrauma, 56

Barrés sign, 682

Barrett's columnar cell esophagitis,
147*f*

Barrett's disease, 151–152

Barrett's esophagus, 141, 150

Basal cell carcinoma (BCC), 370–373, 370*f*, 371*f*, 372*f*

- clinical and histopathologic characteristics, 372
 - treatment, 372–373
- Base deficit, 65
- Baseball (mallet) finger, 607, 608^f
- Basiliximab (Simulect), 351^t, 353
- Battle's sign, 450
- BCC. *See* Basal cell carcinoma (BCC)
- BCG (Bacillus Calmette-Guérin), 659
- Beck's triad, 496
- Begin resuscitation, 114
- Belatacept (Nulojix), 351^t, 353
- Bell's palsy, 560
- Benign colonic disorders
 - diverticular bleeding, 224–225
 - clinical presentation and evaluation of, 225
 - treatment of, 225
 - diverticulosis, 221–223
 - clinical presentation of, 223–224
 - treatment of, 224
- Benign duodenal disease
 - complicated peptic ulcer disease
 - clinical presentation and evaluation, 175–176
 - gastric outlet obstruction, 177
 - hemorrhage, 176–177
 - intractability, 177–179
 - perforation, 176
 - treatment of, 176
 - duodenal polyps, 179
 - uncomplicated duodenal ulcer disease
 - clinical presentation and evaluation, 174
 - diagnostic testing, 174–175
 - treatment, 175
- Benign esophageal lesions, 161–162
- Benign gastric disease
 - acute gastritis, 171
 - gastric polyps, 172
 - gastric ulcer disease, 169
 - classification, 170
 - clinical presentation and evaluation, 170
 - medical treatment, 171

- surgical treatment, 172
- Mallory-Weiss syndrome, 172
- stress gastritis, 171–172
- Benign neoplasms, 268
- Benign positional vertigo, 559
- Benign prostate hyperplasia (BPH)
 - clinical presentation and evaluation of, 637
 - epidemiology of, 636–637
 - treatment for
 - medical therapy, 637
 - minimally invasive techniques, 638
 - surgical therapy, 637–638
- Benign tumors, 206–207
- Benzodiazepines, 121*t*
 - receptor antagonists for hepatic encephalopathy, 331
- Beta-adrenergic antagonists, for aortic dissection, 496
- Bevacizumab, 234
- Bianchi procedure, 211
- Bicarbonate concentration, 20
- Bilateral adenomas, 306
- Bilateral adrenalectomy, for pheochromocytoma, 312
- Bilateral iliac artery aneurysm, 518*f*
- Bilateral reduction mammoplasty, 473, 473*f*
- Bile acids, 243
- Bile duct
 - injury and stricture, 254
 - obstruction, 244
- Biliary atresia
 - clinical presentation and evaluation of, 403
 - pathophysiology of, 403
 - prognosis of, 404
 - treatment for, 403–404
- Biliary colic, 249
- Biliary pancreatitis, 250
- Biliary tract
 - anatomy of, 242
 - bile duct injury and stricture, 254
 - bile duct malignancies, 253
 - brief description of selected procedures
 - endoscopic extraction of CBD stones, 255

- laparoscopic cholecystectomy, 254
- open cholecystectomy and CBD exploration, 254–255
- congenital choledochal cysts, 253–254
- endoscopic retrograde cholangiopancreatogram, 245
- gallbladder cancer, 251–253
- gallstone disease
 - clinical presentation and treatment of, 246–251
 - epidemiology of, 242
 - history and physical examination, 243–244
 - imaging studies, 244–246
 - laboratory tests, 244
 - pathogenesis of, 243
- infections, 82
- magnetic resonance cholangiography, 245
- magnetic resonance cholangiopancreatogram, 250*f*
- percutaneous transhepatic cholangiogram, 245
- Biliopancreatic diversion, 186*f*, 187
- Biliopancreatic limb obstruction, 189
 - abdominal computed tomography of, 189*f*
- Bilirubin, 243
 - hypersecretion of, 243
- Billroth I, 181
- Billroth II procedure, 181
- Billroth II reconstruction, 171*f*
- Bimanual palpation, of spleen, 335, 335*f*
- Bioprotheses, 491
- Biopsy, prostate, 639
- Bisphosphonates, for secondary hyperparathyroidism, 302
- Bites
 - animal, 431
 - human, 431
 - in hand, 82, 465–466, 466*f*
- Black disc, 709
- Bladder
 - anatomy of, 649
 - carcinoma, 659
 - catheterization
 - female, 673–674, 673–674*f*
 - male, 673, 673*f*
 - catheters, 9

- congenital anomalies, 650–652, 650–652^f
- degenerative diseases, 655, 656–657^f, 658^t
- evaluation of, 649–650
- fistulae, 655
- inflammatory diseases, 654–655, 655^t
- malignant diseases, 659
- pancreatic transplants using, 356, 357^f
- trauma in, 653–654, 653–654^f

Bleeding disorders

- acquired, causes of, 40^t
- causes of excessive bleeding
 - damage-control resuscitation, 40–41
 - disseminated intravascular coagulation, 41
 - hypercoagulable state, 42–43
 - increased fibrinolysis, 41–42
 - intraoperative complications, 40
 - massive hemorrhage, 40–41
 - postoperative bleeding, 41
 - preexisting hemostatic defects, 39–40
- congenital, 39^t
- preoperative evaluation of, 39^t

Bleeding ulcer, 175

Blepharoplasty, 475, 475^f

Blind hand dissection, 154

Blind loop syndrome, 181

Blisters, debridement of, 109^f

Blood component therapy

- complications of
 - immunologic transfusion reactions, 44–45
 - metabolic derangements, 44
 - transfusion-related acute lung injury, 45
 - transmission of infectious agents, 45
- transfusion of red blood cells
 - clinical use of activated recombinant factor VII, 44
 - fresh frozen plasma, 43
 - platelets, 43–44
 - triggers, 43
- typing and cross-matching, 43

Blood supply. *See specific organ*

Blood urea nitrogen (BUN), 60, 263

Blow-out fracture, of orbit. *See* Orbital blow-out fractures

Blue toe syndrome, 519

Blunt aortic injury (BAI), 95

- clinical presentation and evaluation of, 494–495
- management of, 495

BMI. *See* Body mass index (BMI)

Body-contouring surgery

- abdominoplasty, 474, 474*f*
- breast surgery, 472–474, 473*f*
- suction-assisted lipectomy, 474

Body mass index (BMI), 183–184

- weight classification and risk of illness based on, 184*t*

Body surface area (BSA), 112

Boerhaave's syndrome, 157

Boerhaave's tear, 157

Bone healing, 593

Bones

- anatomy of hand, 459, 459*f*
- necrosis, 621–622, 622*f*

Borrelia burgdorferi, 621

Botox, 476

Botulinum toxin injection, 476

Bowel obstruction

- symptoms and signs of, 195*t*

Bowel transplantation, 362–363

Bowen's disease, 660, 661*t*

Bowlegs and knock-knees, 611

Boxer's fracture, 462–463, 462*f*, 607–608

BPH. *See* Benign prostate hyperplasia (BPH)

Brachiocephalic artery, 493

Brachytherapy, for prostate cancer, 640

Brain

- anatomy and physiology, 676–678, 677–679*f*
 - blood supply, 678–680
 - brain herniation, 680–681
 - cerebral autoregulation, 680–681
 - cerebral perfusion pressure, 680–681
 - cerebrospinal fluid circulation, 680, 680*f*
 - intracranial pressure, 680–681
- attack and cerebrovascular disease

- aneurysmal subarachnoid hemorrhage, 691–693, 692^f
- intraparenchymal hemorrhage, 690–691, 691^f
- ischemic infarction, 690
- transient ischemic attacks, 689–690
- death, 63, 683
 - organ donation after, 347
- function, criteria to determine cessation, 346, 346^t
- herniation, 680–681
- metastasis, 289
- stem auditory evoked response test, 554
- tumors, 693–695^f
 - primary brain tumors, 695–698, 697^f
 - secondary (metastatic), 693–694
- Branchial cleft anomalies, 581^t
- Branchial cleft cysts, 415, 468
- BRCA1* gene, 281
- BRCA2* gene, 268, 281
- Breast
 - abscess, 81
 - anatomy of, 277–278, 278–279^f
 - benign conditions of
 - cyst, 285, 285^f
 - erythematous breast, 286
 - fibroadenoma, 284–285
 - nipple discharge, 285–286
 - pain, 284
 - cancer, 280–281
 - age-specific probability of, 281^t
 - Breast Imaging Reporting and Data System classification of, 283^t
 - breast mass, evaluation of, 284, 285^f
 - diagnostic evaluation of, 282–283, 283–284^f
 - essential elements of history, 280^t
 - follow-up for, 287
 - guidelines for screening, 282^t
 - physical examination of, 281–282
 - prognostic factors for, 287, 287^t
 - referral for genetic counseling, 281^t
 - risk factors, 280^t
 - staging, 287
 - treatment of, 288–290

- types of, 286–287, 286*f*
- physiology of, 278–279
- reconstruction, 288
- surgery
 - acquired deformities, 469–470, 470*f*
 - aesthetic surgery, 472–474, 473*f*
- Breast implant–associated anaplastic large cell lymphoma (BIA-ALCL), 474
- Breathing
 - assessment, 87
 - for burn patient, 112
- Breslow system, staging and, 377
- Broad-spectrum penicillin, 213
- Bronchitis, 143
- Bronchoalveolar lavage (BAL), 65
- Bronchogenic carcinoma, 504
- Bronchogenic cysts, 394
- Bronchoscopy, 103
- Broselow Pediatric Resuscitation Measuring Tape, 105
- Brown-Séquard syndrome. *See* Lateral spinal cord syndrome
- BSA (body surface area), 112
- Buck's fascia, 659, 660
- Budd-Chiari syndrome, 324
- Buddy taping, 462
- BUN (blood urea nitrogen), 60, 263
- Bupivacaine, 392*t*
- Burn Center, criteria for referral to, 114, 114*t*
- Burns
 - burn injury, 111*f*
 - manifestations of, 110
 - pathophysiology of, 108–110
 - in children, 421, 422*f*
 - definitive care of burn injuries
 - resuscitation period, 114–116
 - of dorsal hand, 110*f*
 - excision and skin grafting, 116–117
 - of “indeterminate” depth, 109
 - infection control, 117–118
 - inhalation injury, pathophysiology of, 110–112
 - initial care of burn patient

- burn center referral, 112–114
- primary survey, 112
- resuscitation, 112
- secondary survey, 112
- stop the burning process, 112
- manifestations of, 110
- nutritional support, 118
 - rehabilitation phase, 118–119
- prevention and treatment of, 118
- principles of fluid resuscitation for, 115*t*
- respiratory support, 116
- shock, 114
- skin disorders, 122–123
- soft tissue surgical infections, 123
- special problems in burn care
 - burn unit treatment of other injuries, 122
 - care of outpatient and minor burns, 120
 - chemical and electrical burns, 119–120
 - treatment of itching and pain, 120–122
- wound coverage period, 116
- Burst fractures
 - thoracic compression and, 708
 - thoracolumbar junction compression, 708
- Buschke-Löwenstein tumor. *See* Giant condyloma acuminatum
- BXO (Balanitis xerotica obliterans), 660, 661*t*
- Bypass procedures
 - in acute arterial occlusion, 530
 - in chronic intestinal ischemia, 527–528
 - in peripheral arterial occlusive disease, 525–526, 526*f*

C

- C1 Jefferson fracture, 706–707
- C2 Hangman's fracture, 707
- C2 odontoid fractures, 707
- C2 traumatic spondylolisthesis, 707
- C3–C7 fractures, 707, 707*f*
- CABG. *See* Coronary artery bypass grafting (CABG)
- Calcaneal bursitis (plantar fasciitis), 602–603
- Calcified fecolith, 411, 411*f*
- Calcineurin inhibitors, for immunosuppression, 352

- Calcium, 19–20
 - stones, 647
- Calcium channel blockers
 - for ischemic heart disease, 486
 - for Raynaud's syndrome, 544
- Calcium gluconate, 273
- Calcium hydroxyapatite, 476–477
- Calcium oxalate, 647
- Calot, triangle of, 242
- Campath (alemtuzumab), 351*t*, 353
- Cancer. *See also specific carcinomas*
 - breast
 - age-specific probability of, 281*t*
 - Breast Imaging Reporting and Data System classification of, 283*t*
 - breast mass, evaluation of, 284, 285*f*
 - diagnostic evaluation of, 282–283, 283–284*f*
 - essential elements of history, 280*t*
 - follow-up for, 287
 - guidelines for screening, 282*t*
 - male, 289
 - physical examination of, 281–282
 - prognostic factors for, 287, 287*t*
 - recurrence, 289
 - referral for genetic counseling, 281*t*
 - risk factors, 280*t*
 - staging, 287
 - treatment of, 288–290
 - types of, 286–287, 286*f*
 - colon and rectum, 231–232
 - clinical presentation and evaluation of, 232–234
 - prognosis for, 235
 - screening for, 232
 - treatment of, 234
- Capsule enteroscopy, 207
- Captopril, 528
- Carbamazepine, 716–717
- Carbohydrates, nutrition requirements of, 24
- Carboxyhemoglobin, 111*t*
- Carcinoid syndrome, 207

- Carcinoid tumors, 207–208
- Cardiac death, donation after, 347
- Cardiac index (CI), 53
- Cardiac output, 481
- Cardiac tamponade, 94
- Cardiac transplant. *See* Heart, transplantation
- Cardiogenic shock, 53–54
 - treatment of, 54
- Cardiomyopathies, 53
- Cardioplegia, 483
- Cardiopulmonary bypass, 482–484, 483^f
- Cardiovascular failure
 - arterial catheterization, 57
 - cardiac arrest, 58–59
 - cardiogenic shock, 57
 - central venous catheterization, 57, 58^f
 - hemodynamic monitoring, 57
 - hemodynamic support, 57
 - intra-aortic balloon pump, 58^f
 - methods of hemodynamic monitoring, 57
 - shock diagnosis, 59^f
 - vasopressors, 57
- Cardiovascular system, elderly, 106
- Cardura (doxazosin), 309, 312, 637
- Carotid stenting, for cerebrovascular disease, 533
- Carpal scaphoid fracture, 595
- Cat scratch fever, 580
- Catecholamines, 62, 312
- Catheter-related blood stream infection (CRBSI), 65
- Cauda equina *vs.* conus medullaris syndrome, 705
- Caustic ingestion, 164^f
- Cavernous hemangiomas, 319
- CBD (common bile duct), 242
- CBF (cerebral blood flow), 89–90
- CD (Cushing’s disease), 306, 697
- CDH. *See* Congenital diaphragmatic hernia (CDH)
- Cecal volvulus, 229
- Cefazolin, 79^t
- Cefotetan, 79^t
- Cefoxitin, 79^t

- Ceftriaxone, 79*t*, 668
- Celiac artery, 260, 260*f*
- Cell-mediated immunity, 106
- CellCept (Mycophenolate mofetil), 351*t*, 352
- Central cord syndrome, 92
- Central nervous system (CNS), 676. *See also* Brain; Spine and spinal cord
- Central spinal cord syndrome, 705
- Central venous pressure (CVP), 479
- Cephalosporin, 213
- Cerebellar function testing, 682
- Cerebral abscess, 694*f*, 699–700
- Cerebral angiography, 683–684
- Cerebral autoregulation, 680–681
- Cerebral blood flow (CBF), 89–90
- Cerebral contusions, 688–689
- Cerebral infection
 - cerebral abscess, 699–700
 - Chiari malformations, 700–701, 700*f*
 - meningitis, 698
 - subdural empyema, 698–699
 - tuberculosis, 698
- Cerebral perfusion pressure (CPP), 90, 680–681, 686
- Cerebrospinal fluid (CSF), 89–90
 - circulation, 680, 680*f*
 - rhinorrhea, 450
 - traumatic leak, 689
- Cerebrovascular disease, brain attack and
 - aneurysmal subarachnoid hemorrhage, 691–693, 692*f*
 - intraparenchymal hemorrhage, 690–691, 691*f*
 - ischemic infarction, 690
 - transient ischemic attacks, 689–690
- Cerebrovascular insufficiency, 530–531, 531*f*
 - clinical presentation of, 531–533, 532–533*f*
 - treatment for, 533–534
- Cervical adenitis, 579–580
- Cervical cysts, 580–581
- Cervical esophageal injury, 156, 157
 - initial symptoms of, 157
 - treatment of, 157
- Cervical fractures, vertebral artery with, 708

- Cervical lymphadenitis, acute, 415
- Cervical stenosis, 710–711
- Cervicofacial rhytidectomy. *See* Facelift
- Cesarean section, trauma and, 105
- Cetuximab, 234
- Charcot triad, 249
- Chemical burns, 119–120
- Chemical peels, 476
- Chemoprevention, 231
- Chemoradiation, 156
- Chemotherapy, 234
 - for breast cancer, 289
 - for neuroblastoma, 418
 - oncology and, 368–369
 - side effects of, 290
- Chest injuries, in children, 420
- Chest tubes, 9
- Chest wall
 - deformities
 - clinical presentation and evaluation of, 413–414
 - complications of, 414
 - pathophysiology of, 413, 414^f
 - treatment for, 414
 - tumors, 502, 503^t
- CHI. *See* Closed head injury (CHI)
- Chiari malformations, 700–701, 700^f
- Child abuse, 421, 423^t
- Choanal atresia, 565
- Cholangiocarcinoma, 322
 - prognosis for, 253
- Cholangitis, acute, 249
- Cholecystitis
 - acute, 82, 244, 246–248, 247^f
 - diagnosis of, 248
 - initial management of, 248
 - patients with, 248
 - chronic, 248–249
- Choledochal cyst
 - clinical presentation and evaluation of, 403
 - congenital, 253–254

- pathophysiology of, 403
 - prognosis of, 404
 - treatment for, 403–404
- Choledocholithiasis, 249
 - management of, 249
- Cholelithiasis, 189, 251
 - complications of, 252^t
- Cholesteatoma, 556, 559
- Cholestyramine, 181, 183^t, 403
- Chondrosarcoma, 502
- Chordee, 668
- Chronic cough, 571–572
- Chronic illnesses, 72
- Chronic intestinal ischemia, 527^f
 - clinical manifestations and diagnosis of, 527
 - treatment for, 527–528
- Chronic kidney disease (CKD), 2
- Chronic lymphadenopathy, 415
- Chronic osteomyelitis, 617
- Chronic pain
 - definition of, 136
- Chronic rejection, after transplantation, 350
- Chronic sinusitis, 565–566
- Chronic venous insufficiency
 - diagnosis of, 540
 - treatment for, 541, 542^f
- Chronic wounds, 72
 - management of, 72
- Chronically incarcerated hernias, 127–128
- CI (cardiac index), 53
- Cinacalcet, 302
- Circle of Willis, 678
- Circulation
 - assessment, 88, 88^t
 - for burn patient, 112
- Circulatory arrest, 497
- Circumcision, 405, 663–664, 663^f
- Cirrhosis
 - Child-Pugh classification and Model for End-stage Liver Disease, 3, 4^t
 - hepatocellular carcinoma and, 322

- CKD (chronic kidney disease), 2
- Clarithromycin-based triple therapy, 175
- Clark system, staging and, 377
- Claudication, 521
- Cleft lip, 467–468, 468*f*
- Cleft palate, 467–468, 468*f*
- Clindamycin, 286
- Clonidine, 121*t*
- Clopidogrel (Plavix), 40, 43–44, 533
- Closed fracture, 586
- Closed head injury (CHI)
 - closed skull fractures, 687
 - concussion, 686–687
 - contusions and intraparenchymal hematomas, 688–689
 - epidural hematomas, 688, 688*f*
 - subdural hematomas, 687–688, 687*f*
- Closed skull fractures, 687
- Closed suction drains, 9
- Clostridial cellulitis, 80
- Clostridial myonecrosis, 80
- Club foot, congenital, 614–615
- Cluster headache, 716
- CMG (cystometrogram), 649
- CNS. *See* Central nervous system (CNS)
- Coagulation necrosis, 109
- Cobblestoning, 227*f*
- Cohen procedure, 651
- Collagen deposition, 70
- Collateral ligament damage, 606
- Colles fracture, 595*t*
- Collis gastroplasty procedure, 150, 151*f*
- Colloid/mucinous carcinoma, 287
- Colon
 - adenocarcinoma of, 232*f*
 - anatomy of, 216–218
 - blood supply of, 217, 217*f*
 - cancer, 233*t*
 - indicated operative resection for, 233*f*
 - digestive function of, 219
 - endoscopic decompression of, 230

- endoscopic evaluation of, 223
- endoscopy, 220^f
- evaluation of, 220–221
- injury, 100–101
- innervation of, 217
- interposition, 153
- obstruction, 398–399, 399^f
- permit herniation of, 189
- wall, layers of, 216^f
- Colonic ischemia, 518–519
- Colonic motility, 219
- Colonic perforation with diffuse peritonitis, 83
- Colonic volvulus, 229–230
- Colorectal cancers, 231
 - metastasis, 322
- Colorectal obstruction, congenital, 398–399, 399^f
- Colostomy, lateral and anterior appearance of, 222^f
- Colovesical fistula, 223
- Comminuted fractures, 587^f
- Common bile duct (CBD), 242
- Community-acquired infections, 77
 - acute peritonitis, 82–83, 83^f
 - biliary tract infections, 82
 - breast abscess, 81
 - foot infections, 82
 - hand infections, 81–82
 - perirectal abscess, 81
 - skin and soft-tissue infections, 79–80, 80^t
 - tetanus, 80–81, 81^t
- Compartment syndrome, 104, 471, 600–601
- Compliance, 656
- Complicated peptic ulcer disease
 - clinical presentation and evaluation, 175–176
 - gastric outlet obstruction, 177
 - hemorrhage, 176–177
 - intractability, 177–179
 - perforation, 176
 - treatment of, 176
- Composite flaps, 435–436, 439^f
- Compression neuropathy, 466–467

Compressive face mask, 118, 118*f*

Computed tomography (CT)

- for abdominal injuries, 420, 421*f*
- for acute peritonitis, 82–83, 83*f*
- for adrenal cortical carcinoma, 307
- for blunt aortic injury, 95, 96*f*, 495
- of calcific abdominal aortic artery, 517*f*
- for cranial and cerebrovascular disease, 684
- for diaphragm injury, 100*f*
- for disc herniation, 709*f*
- for hepatic adenoma, 320, 320*f*
- for intradural intramedullary spine tumors, 715
- for liver injury, 98, 99*f*
- for penetrating neck injury, 103
- for prostate cancer, 640
- for pulmonary embolism, 539
- for renal masses, 645
- for renal stones, 647
- for spine and spinal cord disease, 705
- for spleen, 336–337, 337*f*
- for splenic injury, 99, 99–100*f*
- for surgical site infections, 78

Computed tomography angiography (CTA)

- for aortic dissection, 496, 497*f*
- for cerebrovascular disease, 533, 533*f*
- for chronic intestinal ischemia, 528
- for peripheral arterial occlusive disease, 523
- portal hypertension for, 329*f*
- for spleen, 337

Concussion, 686–687

Conductive hearing loss, 553

Congenital diaphragmatic hernia (CDH)

- clinical presentation and evaluation of, 393, 393*f*
- embryology of, 393
- pathophysiology of, 393
- prognosis of, 394
- treatment for, 393–394

Congenital gastrointestinal obstruction

- clinical presentation and evaluation of, 395, 396*f*

- differential diagnosis of, 396–397*t*
 - treatment for
 - colon obstruction, 398–399, 399*f*
 - duodenal obstruction, 396–397, 398–399*f*
 - small intestinal obstruction,
 - 397–398, 399*f*
- Congenital lobar emphysema, 394
- Congenital lymphedema, 545
- Congenital pulmonary airway malformation (CPAM), 394
- Conjunctival scarring, 123
- CONKO-1 trial, 271
- Connective tissue disorders, 494
- Conn's syndrome. *See* Primary aldosteronism
- Consensus formula, 114, 115*t*
- Contaminated wounds, 431
- Continuous positive airway pressure (CPAP), 56, 569
- Contusions, 431, 688–689
- Conus medullaris syndrome, cauda equina *vs.*, 705
- “Cookbook” approach, 469
- Coombs test, 338
- Core-needle biopsy, 367, 379
- Coronary angiography, 485, 486*f*
- Coronary artery bypass grafting (CABG), 487, 488*f*
 - postoperative complications, 488–490, 489*f*
 - preoperative and postoperative care, 488
 - prognosis of, 490
- Cortical-sparing adrenalectomy, for pheochromocytoma, 312
- Corticosteroids
 - for cerebral abscess, 700
 - for immunosuppression, 351*t*, 352
- Cortisol, 305
- Cortisone, 305*t*
- Coudé catheter, 673, 674*f*
- Coumadin. *See* Warfarin
- Courvoisier sign, 244
- CPAM (congenital pulmonary airway malformation), 394
- CPAP (continuous positive airway pressure), 56, 569
- CPP (cerebral perfusion pressure), 90, 680–681, 686
- Crampy abdominal pain, 180

Cranial and cerebrovascular disease

brain attack and cerebrovascular disease

aneurysmal subarachnoid hemorrhage, 691–693, 692^f

intraparenchymal hemorrhage, 690–691, 691^f

ischemic infarction, 690

transient ischemic attacks, 689–690

brain tumors, 693–695^f

primary brain tumors, 695–698, 697^f

secondary (metastatic), 693–694

cerebral infection

cerebral abscess, 699–700

Chiari malformations, 700–701, 700^f

meningitis, 698

subdural empyema, 698–699

tuberculosis, 698

dementia, 702

epilepsy, 701

evaluation of

lumbar puncture, 683

neuroimaging, 683–684

neurologic examination, 681–683, 681–682^t

head injury, 684–685

cerebral perfusion pressure, 686

closed, 686–689, 687–688^f

evaluation of acute injuries, 685

intracranial pressure monitoring and control, 685–686, 686^t

penetrating, 689

scalp lacerations, 689

traumatic cerebrospinal fluid leak, 689

movement disorders, 701–702

Cranial vault fractures, 687

Craniotomy, 698

CRBSI (atheter-related blood stream infection), 65

Cricothyroidotomy, open, 87, 88^f

Cricothyrotomy, 583

Critical stenosis, 528

Crohn's colitis, 227^f, 228^t

Crohn's disease, 213, 242

small intestine

clinical presentation, 201

- complications, 204
- differential diagnosis, 201
- medical therapy, 201–203
- pathophysiology, 200–201
- significance and incidence, 199–200
- surgical therapy, 203–204
- Croup, 574
- Cryotherapy, for prostate cancer, 640
- Cryovein, 526
- Cryptorchid testis, 408–409, 408–409*f*
- Cryptorchidism, 669
 - clinical presentation and evaluation of, 408–409, 408*f*
 - pathophysiology of, 408
 - prognosis of, 409
 - treatment for, 409, 409*f*
- CS. *See* Cushing’s syndrome (CS)
- CSF. *See* Cerebrospinal fluid (CSF)
- CT. *See* Computed tomography (CT)
- CTA. *See* Computed tomography angiography (CTA)
- Cushing’s disease (CD), 306, 697
- Cushing’s syndrome (CS)
 - clinical presentation of, 306
 - diagnosis of, 306
 - primary adrenal, 306
- CVP (central venous pressure), 479
- Cyanide, 111
- Cyanide toxicity, 112
- Cyclooxygenase (COX) inhibitors, 169
- Cyclophosphamide, 289
 - for hemangiomas, 416
- Cyclosporine (Sandimmune, Neoral, Gengraf), 351*t*, 352
- Cystadenocarcinoma, 323
- Cystadenomas, 323
- Cystic duct, 242
- Cystic hygromas, 415
- Cystic neoplasms, 323
- Cysticercosis, 698
- Cystine stones, 647
- Cystometrogram (CMG), 649
- Cystoscopy, 223, 637, 649

Cystourethroscopy, 649
Cysts. *See specific cysts*
Cytomegalovirus (CMV) infection, 355
Cytopenia and, 340
Cytotoxic chemotherapy, for breast cancer, 289

D

Daclizumab (Zenapax, Zinbryta), 351*t*, 353
Damage control laparotomy, 101
Damage-control resuscitation (DCR), 41
 bleeding and, 40–41
Danazol, 284
Dapsone, 122
DCD (donations after cardiac death),
346
DCIS (ductal cancer *in situ*), 286
DCR (damage-control resuscitation), 41
Debridement of blisters, 109*f*
Debridement of devitalized tissue, 122
Deep inferior epigastric perforator (DIEP), 470
Deep partial-thickness burns, 120
Deep-space infections, 465
Deep vein thrombosis (DVT), 65
 clinical presentation of, 536–537, 537*f*
 diagnosis of, 537, 538*f*
 prophylaxis, 537–538
 prophylaxis for, 9, 65
 treatment for, 538
Defecation, 219
Degenerative spine disease
 cervical stenosis, 710–711
 disc degeneration and herniation, 708–710, 709*f*, 710*t*
 foraminal compression syndrome, 710
 lumbar stenosis, 711
 spondylolysis and spondylolisthesis, 711
Dehiscence, 10
Dehydroxylated bile acids, 242
Delayed primary closure (DPC), 71
 wound healing, 71
Delirium, 63

- DeMeester score, 144
- Dementia, 702
- Dental occlusion, 443
- DermACELL, 433
- DermaMatrix, 433
- DermaSpan, 433
- Dermatofibrosarcoma protuberans (DFSP), 383, 384^f
- Dermoids, 715
 - cyst, 415, 581
- Desmoid (aggressive fibromatosis), 383–384, 384^f
- Detrusor sphincter dyssynergia, 658–659
- Dexmedetomidine, 121^t
- DFSP (dermatofibrosarcoma protuberans), 383, 384^f
- Diabetes mellitus, 72
 - hyperglycemia of, 72
 - perioperative management of patient with, 4–5
- Diabetic foot infections, 82
- Diabetic ketoacidosis (DKA), 5
- Diabetic ulcerations, 521
- Dialysis, 60, 61^f, 353
- Diaphragm, 100, 100^f
- Diaphysis, 586
- Diatrizoate (Gastrografin), 397–398
- Diazepam, 121, 121^t
- DIC (disseminated intravascular coagulation), 40
- Dicloxacillin, 286
- DIEP (deep inferior epigastric perforator), 470
- Digestive tract surgery, nutrition concerns for, 35–36^t, 36^f
- Digital rectal examination of prostate cancer, 638, 638^f
- Dilantin, 122
- Dimethyl sulfoxide, 655
- Diphenoxylate hydrochloride, 183^t
- Disability, assessment, 88–89, 89^t
- Disc degeneration, 708–710, 709^f, 710^t
- Disc herniation, 623–624, 708–710
 - computed tomography for, 709^f
 - signs of, 710^t
- Discitis, 715–716
- Disseminated intravascular coagulation (DIC), 40
- Dissolution therapy, 249

- Distal cholangiocarcinomas, 253
- Distal radius fracture, 595–596
- Distended appendix, 212, 212^f
- Distributive shock, 49–52
 - adrenal crisis, 52
 - anaphylactic shock, 52
 - definition of, 49
 - neurogenic shock, 51–52
 - septic shock, 49–51
- Ditropan (oxybutynin), 656
- Diverticular disease
 - indications for surgery in, 224^f
 - operative therapy for, 224^f
- Diverticular perforation, 223, 223^f
- Diverticulitis, acute, 223
- Diverticulosis, 221–223
 - clinical presentation of, 223–224
 - mucosal herniation characteristic of, 222^f
 - treatment of, 224
- DKA (Diabetic ketoacidosis), 5
- Dobutamine, 54, 488
- Docetaxel, 289
- Documentation
 - notes, 7–8
 - physician's orders, 8
- Doll's eyes, 682
- Donations after cardiac death (DCD), 346
- Donor duodenal C-loop, 356
- Donor management, 348
- Donor Profile Index (KDPI) score, 347
- Donor-specific anti-HLA antibodies (DSAs), 349
- Donut cushions, 237
- Dopamine, 6, 488, 686
- Dorsal pancreatic buds, 257, 258^f
- Dorsal slit, 663–664, 663^f
- “Double-barreled” aorta, 520
- “Double-bubble” sign, 397, 399^f
- Double-opposing Z-plasty technique, 468
- Doxazosin (Cardura), 309, 312, 637
- Doxorubicin, 322

- Doxycycline, 668
- DPC. *See* Delayed primary closure (DPC)
- Drains. *See* Tubes and drains
- Drowning, 105
- Drug exposure, 122
- Duct ectasia, 285
- Ductal cancer *in situ* (DCIS), 286
- Ductal epithelium, 268
- Ductal injury, 254
- Duodenum
 - anatomy of, 167–168
 - atresia, 396*t*
 - obstruction, 396–397, 398–399*f*
 - pancreatic neuroendocrine tumors, 310–311, 310*t*
 - polyps, 179
 - ulcers, 176
- Dupuytren's disease, 466
- Dura mater, 89
- Dural arteriovenous fistula, 711–712
- Dutasteride (Avodart), 637
- DVT. *See* Deep vein thrombosis (DVT)
- Dypor, 476
- Dyspepsia, 248
- Dysphagia, 123, 567–568, 573
 - immediate improvement of, 156
- Dysplasia
 - development of, 148
 - management of, 148

E

- EA. *See* Esophageal atresia (EA)
- Ear
 - anatomy, 548–549, 548*f*, 549*f*, 550*f*
 - clinical presentation, diagnosis, and treatment
 - cholesteatoma, 559
 - congenital anomalies, 556
 - ear trauma, 556, 557*f*, 557*t*
 - facial nerve, diseases of the, 560, 560*t*
 - neoplasms, 560
 - otitis externa, 556–558

- otitis media, 558–559, 558*t*, 559*t*
- otosclerosis, 559
- sensorineural hearing loss, 559
- vestibular pathology, 559–560
- deformities, congenital, 469
- evaluation of
 - hearing loss, 553–555, 553*t*
 - otalgia, 555, 555*t*
 - otorrhea, 555–556
 - tinnitus, 555, 555*t*
 - vertigo, 556, 556*t*
- physical examination, 551–553, 552*f*
- physiology, 549–551, 551*f*, 552*f*
- trauma, 556, 557*f*, 557*t*
- EBW (excess body weight), 186
- Ecchymoses, 135
- ECG (electrocardiogram), 485
- ECMO (extracorporeal membrane oxygenation), 391
- Ectopic thyroid, 415
- Ectropion, 123
- Edema formation, 114
- EGD (esophagogastroduodenoscopy), 272
- Eisenmenger's syndrome, 361
- Elderly
 - cardiovascular system in, 106
 - perioperative management of, 6
 - personal violence in, 105
 - renal function in, 106
 - thermoregulatory mechanisms in, 106
 - trauma in, 105–106
- Electrical burns, 119–120
- Electrical injuries, 116*f*, 119
- Electrocardiogram (ECG), 485
- Electrocution, 112
- Electronystagmography, 556
- Electrophysiologic audiometry, 554
- Embolectomy, 683–684
- Embolization, 683–684
- Emergency care, facial trauma, 441
- Emotional support, pediatric surgery,

- Emphysematous cholecystitis, acute, 248
- Emphysematous pyelonephritis, 644
- Empyema, 78, 501, 502*f*
- EN (enteral nutrition), 28–29
- “En-bloc” resection, 153
- Encephalopathy, 60
- End-stage liver disease
 - and kidney transplantation. *See* Kidneys, transplantation
 - liver transplantation and. *See under* Liver
- Endarterectomy
 - for acute arterial occlusion, 530
 - for chronic intestinal ischemia, 527
 - for peripheral arterial occlusive disease, 525
- Endoanal advancement flaps, 238
- Endocrine, 261
 - dysfunction
 - adrenal, 61–62
 - glucose disorders, 62
 - thyroid disorders, 62–63
- Endocrinologic syndromes, 672
- Endoleak, 519
- Endoscopic retrograde cholangiopancreatography (ERCP), 258
- Endoscopic therapy, 508
 - variceal bleeding for, 327, 330*f*
 - for vesicoureteral reflux, 651
- Endothelium, 512
- Endotracheal intubation, 390
 - for congenital diaphragmatic hernia, 393
- Endovascular aortic stent graft, 516, 519*f*
- Endovascular repair, of abdominal aortic artery, 517
- Endovascular therapy, for peripheral arterial occlusive disease, 523–525, 524*f*
- Endovenous closure with radiofrequency ablation (RFA), 540, 541*f*
- Energy homeostasis, 182, 183*f*
- Enhanced recovery after surgery (ERAS) protocols, 35
- Enophthalmos, 445, 446
- Enteral nutrition (EN), 28–29
 - complications, 32–33*t*
- Enteral nutrition, 389–390, 390*t*
- Enteric drainage, 356, 357*f*

- EOAEs (evoked otoacoustic emissions) test, 554
- Ependymomas, 695–696, 715
- Epidermal allografts, 117
- Epidermal burns, 108–109, 120
- Epidermoids, 715
 - cyst, 415
- Epidural abscess, 716
- Epidural hematoma, 90*f*, 684, 688, 688*f*, 712
- Epigastric vessels, 125
- Epiglottitis, 574
- Epilepsy, 701
- Epinephrine, 305*t*, 392*t*, 488, 686
- Epiphrenic diverticula, 161
- Epiphysis, 586
- Epistaxis, 448, 563
- Epithelial benign lesions, 207
- ERAS (enhanced recovery after surgery) protocols, 35
- ERCP (endoscopic retrograde cholangiopancreatography), 258
- Erectile dysfunction
 - endocrinologic syndromes, 672
 - hyperprolactinemia, 672
 - neuropathic lesions, 672
 - psychogenic factors, 672
 - treatment for, 672–673
 - vasculogenic disorders, 672
- Erectile impotence, 672–673
- Ertapenem, 79*t*
- Erythematous breast, 286
- Erythroplasia of Queyrat, 660, 661*t*
- Eschar, 109
- Escharotomies, 115–116
 - of upper extremity, 116*f*
- Esophageal atresia (EA), 394*f*
 - clinical presentation and evaluation of, 395
 - complications of, 395
 - pathophysiology of, 395
 - prognosis of, 395
 - treatment for, 395
- Esophagogastroduodenoscopy (EGD), 272
- Esophagus

- anatomy from surgeon's perspective, 142*f*
- anterior view with lung, 141*f*
- arterial supply to, 140, 144*f*
- barium esophagography, 144
- benign esophageal lesions, 161–162
- cancer, 151–156
 - criteria for early stage of, 152*t*
 - histologic confirmation of, 152
 - mortality rate for, 151
 - palliative interventions for, 156
 - surgical treatment of, 152
 - treatment and outcome of, 149*f*
 - types of, 151
 - workup for, 152
- clinical presentation and signs, 142–144
- constriction, 143*f*
- diaphragm, 140
- diverticula, 161
- endoscopic ultrasound, 146–147, 147*f*
- esophageal diseases
 - esophageal carcinoma, 151–156
 - gastroesophageal reflux disease, 148–151
- esophageal motility disorders
 - achalasia, 158–160
 - esophageal diverticula, 161
 - major and minor disorders of peristalsis, 160–161
- esophageal perforation
 - cervical esophageal injury, 156
 - medical management of, 157
 - surgical principles for managing, 157
 - thoracic esophageal injury, 157
- esophageal pH monitoring, 144, 149*f*
- exclusion, 157
- food impaction, 143*f*
- foreign body ingestion, 162
- general anatomy of, 140
- hiatal hernias, 157–158
- histology of, 141
- imaging studies of, 145

- ingestion of caustic materials, 162–163
 - evaluation, 163–164
 - treatment, 164
- innervation of, 140–141
- lymphatic drainage, 140, 146^f
- manometry, 148
- peristaltic activity, 148^f
- physiology of, 142
- resection
 - laparoscopic techniques for, 155
 - Lewis approach for, 154^f
 - transhiatal approach for, 153–154
- residual material in, 142
- sphincter, 149^f
- substitutes, 153
- upper endoscopy, 145–146
- varices. *See also* Variceal bleeding
 - bleeding from, 326
 - endoscopic ligation of, 330^f
- venous drainage, 140, 145^f
- wall, imaging of, 146

ESPAC-1 trial, 271

Estrogen, 305^t

ESWL (extracorporeal shock wave lithotripsy), 249, 647

Euthyroid sick syndrome, 63

Everolimus (Zortress), 351^t, 352

Evoked otoacoustic emissions (EOAEs) test, 554

Excess body weight (EBW), 186

Excisional biopsy, 367

Exemestane, 289

Exercise compartment syndrome (shin splints), 603–604

Exocrine, 260

Exposure, assessment, 89

Expressive (nonfluent) aphasia, 676

Exstrophy, of bladder, 651

Extensor anatomy and examination, 454, 457, 458^f

Extensor digitorum communis, 454

Extensor tendon

- anatomy of, 457, 458^f
- injuries, 461–462, 462^f

- External fixation devices, 592
- External hemorrhoids, 237
- External ring, 132
- Extracorporeal cardiopulmonary bypass circuit, 483*f*
- Extracorporeal membrane oxygenation (ECMO), 391
- Extracorporeal shock wave lithotripsy (ESWL), 249, 647
- Extrahepatic bile ducts, anatomy of, 243*f*
- Extrahepatic cholangiocarcinoma, 253
- Extramedullary hematopoiesis
 - and hypersplenism, 341
 - spleen's role, 334
- Extraparenchymal benign tumors, 696–698, 697–698*f*
- Extremity trauma, 103–104
- Exudative pleural fluid, 500, 500*t*
- Eyelids, recontouring, 475

F

- Facelift, 475, 475*f*
- Facet joints, lumbar spine, 623
- Facial fractures
 - cerebrospinal fluid rhinorrhea, 450
 - general principles of, 442–443
 - mandibular fractures, 443*f*
 - complications of, 445
 - evaluation of, 443–444
 - special cases, 445
 - treatment for, 444–445
 - maxillary fractures
 - Lefort I fractures, 448, 449*f*
 - Lefort II fractures, 448–449, 449*f*
 - Lefort III fractures, 449–450, 449–450*f*
 - nasal and nasoethmoidal fractures
 - complications of, 448
 - evaluation of, 448
 - treatment for, 448
 - orbital blow-out fractures, 446
 - evaluation of, 447, 447*f*
 - treatment for, 447–448
 - panfacial fractures, 450, 451*f*
 - zygomatic maxillary complex fractures

- complications of, 446
 - evaluation of, 445, 446*f*
 - treatment for, 445
- Facial nerve, 551. *See also* Ear
 - diseases of the, 560, 560*t*
 - testing, 682
- Facial trauma
 - emergency care, 441
 - facial fractures. *See* Facial fractures
 - soft tissue defects, 441–442, 442*f*
- Failed medical therapy, 486
- False lumen, 495
- Falx cerebri, 676
- Familial adenomatous polyposis (FAP), 179
- Familial atypical multiple mole–melanoma (FAMMM) syndrome, 268
- Familial hypercalcemic hypocalciuria (FHH), 301
- Familial multiple endocrine neoplasia syndromes type 1, 310
- FAP (familial adenomatous polyposis), 179
- Fascial excision, 116–117, 117*f*
- Fasciocutaneous flaps, 436
- Fasciotomies, 104, 116
- FAST (focused assessment with sonography in trauma), 97, 98*f*
- Fecal continence, physiology of, 219
- Fecal fistula, 213
- Felon, 81, 464, 465*f*
- Felty's syndrome, 341
- Femoral artery aneurysms, 520
- Femoral hernias, 134
- Femoral shaft fractures, 104, 598, 598*f*
- Femoropopliteal occlusive disease, 520
- Fentanyl, 120–121, 121*t*, 392*t*
- Fever, 10–11, 77, 77*t*, 122
- FFP (fresh frozen plasma), 41
- FHH (familial hypercalcemic hypocalciuria), 301
- Fiberoptic bronchoscopy, 112
- Fibrinolysis, 538
 - bleeding and, 41–42
- Fibroadenoma, 284–285
- Fibromas, 438, 440
- Fibromuscular dysplasia, 528, 528*f*

- treatment for, 529
- Fibrous dysplasia, 502
- Filum terminale, 715
- Finasteride (Proscar), 637
- Fine-needle aspiration (FNA) cytology
 - in malignant neoplasms of the salivary glands, 579
 - in thyroid nodule evaluation, 294, 294*f*, 296*f*
- Fine-needle aspiration biopsy (FNAB), 366
- Fingertip injuries, 463
- Fistula. *See also specific fistulas*
 - formation, 223
 - primary treatment for, 224
- 5-fluorouracil, 289
- FK-506 (tacrolimus), 351*t*, 352
- Flail chest, 94, 502
- Flame burns, 112
- Flank, defined, 96
- Flaps
 - axial-pattern, 435, 437*f*
 - composite, 435–436, 439*f*
 - defined, 435
 - in microvascular surgery, 436, 439, 440*f*
 - random-pattern skin, 435, 436*f*
 - tissue expansion, 435, 438*f*
 - Z-plasty, 435, 437*f*
- Flash burns, 111
- Flat feet, 611–613
- Flexor anatomy and examination, 452, 454, 456–457*f*
- Flexor digitorum profundus, 452, 457*f*
- Flexor digitorum superficialis, 452, 457*f*
- Flexor tendon injuries, 461, 461*f*
- Flomax (tamsulosin), 637
- Flow-directed pulmonary artery catheter, 479, 480–481*f*
- Fluid accumulation, 116*f*
- Fluid and electrolytes
 - management
 - maintenance requirements, 388*t*
 - in pediatric patients, 388–389, 388*f*
 - replacement of deficits, 389*t*
 - normal physiology

- potassium, 14
- sodium, 14
- total body water and compartments, 14
- nutrition requirements of, 25
- in perioperative period, 14–15, 15^t
- in surgical patient, disorders
 - acid–base balance, 20–21
 - calcium balance, 18–19
 - hypercalcemia, 18–19
 - hyperkalemia, 17–18
 - hypermagnesemia, 19
 - hyponatremia, 17
 - hyperphosphatemia, 20
 - hypocalcemia, 18–19
 - hypokalemia, 17
 - hypomagnesemia, 19
 - hyponatremia, 16–17
 - hypophosphatemia, 19–20
 - magnesium balance, 19
 - metabolic acidosis, 20–21
 - metabolic alkalosis, 21
 - phosphate balance, 19–20
 - potassium balance, 17–18
 - respiratory acidosis, 20
 - respiratory alkalosis, 21
 - sodium balance, 16–17
 - volume depletion, 15–16
 - volume excess, 16
- in surgical patient, magnesium balance, 19
- Fluid collections, acute, 262^t
- Fluid resuscitation, 115
- Fluoroquinolone, 213
- FNA cytology. *See* Fine-needle aspiration (FNA) cytology
- FNAB (fine-needle aspiration biopsy), 366
- FNH (focal nodular hyperplasia), 320
- Focal nodular hyperplasia (FNH), 320
- Focused assessment with sonography in trauma (FAST), 97, 98^f
- Foley catheter, 9, 102
 - trauma in bladder, 654
- Follicle, 292

- Follicular carcinoma, 298–299
- Food impaction, 143*f*
- Foot infections, 82
- Foramen magnum, 677
- Foraminal compression syndrome, 710
- Foregut duplication cysts, 394
- Foreign body
 - aspiration in children, 422–423, 423*f*
 - ingestion, 162
 - in children, 423–424, 423–424*f*
 - penetrating trauma with, 97, 97*f*
- Fournier's gangrene, 123, 670
- Fractures. *See specific fractures*
- Free muscle flap, 436, 440*f*
- Fresh frozen plasma (FFP), 41, 43
- Friable ulcers, 176
- Frostbite
 - ear, 556
 - hand, 464
- Full-thickness burns, 109–110, 110*f*, 421
- Full-thickness skin graft, 433, 434*f*
 - vs.* split-thickness skin graft, 435*f*
- Fulminant hepatic failure, 332–333
- Fungal osteomyelitis, 715
- Funnel chest. *See* Pectus excavatum
- Fusiform atherosclerotic aneurysm, 514, 515*f*

G

- Gabapentin, 122
- Gait, 632–633
- Gallbladder
 - anatomy of, 243*f*
 - cancer, 251–253
- Gallstone
 - disease
 - clinical presentation and treatment of, 246–251
 - epidemiology of, 242
 - hallmark of, 243
 - history and physical examination, 243–244
 - imaging studies, 244–246

- laboratory tests, 244
- pathogenesis of, 243
- ileus, 250–251, 251*f*
- pancreatitis, 265
- Gamekeeper's thumb, 607
- Ganglion cyst, 466
- Gangrene, 80
 - Fournier's, 123, 670
 - Meleney, 123
- Gangrenous cholecystitis, acute, 248
- GAS (group-A streptococci) infection, 80
- Gas-bloat syndrome, 413
- Gastric adenocarcinoma, 172
- Gastric atony, 182
- Gastric band, 190, 190*f*
 - intraoperative photo, 191*f*
 - upper endoscopy, 191*f*
- Gastric distention, 420
- Gastric emptying, 148, 177*f*, 178*f*, 180, 182
- Gastric erosion, 61
- Gastric lymphoma, 174
- Gastric mucosa, 209
- Gastric mucosal protection, 168
- Gastric outlet obstruction, 175, 177
- Gastric polyps, 172
- Gastric ulcer disease, 169
 - classification of, 170
 - clinical presentation and evaluation of, 170
 - medical treatment for, 171
 - surgical treatment for, 172
- Gastrin levels, 272–273
- Gastrinoma, 179, 272–273
 - triangle, 272*f*, 310, 310*t*
- Gastritis, acute, 171
- Gastroduodenal artery (GDA), 258
- Gastroduodenal ulcers, 83
- Gastroesophageal flap, 151*f*
- Gastroesophageal reflux (GER), 413
- Gastroesophageal reflux disease (GERD)
 - aggressive workup of, 148

- anatomic cause of, 150
- antireflux procedures, 150*t*
- Barrett's esophagus from, 151
- behavioral modifications for treating, 150*t*
- complications of, 148
- diagnosis of, 148
- endoscopic ultrasound (EUS), 149*f*
- "less invasive" laparoscopic procedures for, 149
- surgical treatment, 150
- symptoms of, 148
- therapies for, 148–149
- Gastrografin, 170
- Gastrointestinal bleeding, 413
- Gastrointestinal integrity, 61
- Gastrointestinal stromal tumor (GIST), 209, 383, 383*f*
- Gastrointestinal tract tubes, 8
- Gastrojejunostomy anastomosis, 182
- Gastroparesis, 4
- Gastroschisis
 - clinical presentation of, 404
 - embryology of, 404
 - pathophysiology of, 404
 - prognosis of, 405
 - treatment for, 404–405, 405*f*
- Gastrostomy tubes, 8
- GBM (Glioblastoma multiforme), 693*f*, 696
- GCA (giant cell arteritis), 494
- GCS (Glasgow Coma Scale), 88–89, 89*t*, 681, 681*t*
- GDA (gastroduodenal artery), 258
- Genetic counseling
 - referral for, 281, 281*t*
 - for RET mutation testing, 312
- Genetic testing, for multiple endocrine neoplasia syndrome type 2B, 312–313
- Gengraf (cyclosporine), 351*t*, 352
- Genitourinary injuries, pelvic fractures and, 102
- Genitourinary tuberculosis, 645
- Gentilation, 393
- Genu valgum, 588
- Genu varum, 588
- GER (gastroesophageal reflux), 413

GERD. *See* Gastroesophageal reflux disease (GERD)

Geriatrics. *See* Elderly

Germ cell tumors

- staging of, 671*t*
- of testicle, 670

Giant cell arteritis (GCA), 494

Giant cell tumor, 466

Giant condyloma acuminatum, 371, 660, 661*t*

Giant hemangiomas, 319

GIST (gastrointestinal stromal tumors), 209, 383, 383*f*

Glasgow Coma Scale (GCS), 88–89, 89*t*, 681, 681*t*

Glasgow Coma Scale, 63

Gleason scores, 639

Glenn-Anderson technique, 650, 651*f*

Glial tumors, 695–696

Glioblastoma multiforme (GBM), 693*f*, 696

Gliomas, 695–696

Globus hystericus, 143

Glomerulations, 655

Glucagonomas, 273, 310*t*, 311

Glucocorticoids, for immunosuppression, 352

Glucose disorders, 62

Gomco clamp, 663

Gonococcal Urethritis, 668

Gonorrhea, 668

GraftJacket, 433

Granulation bed, 71*f*

Granulation tissue, 70

Granulomatous cervical adenitis, 580

Graves' disease

- clinical presentation and evaluation of, 297
- treatment for, 297

Great vessels

- anatomy of, 493
- pathophysiology of
 - aneurysm, 497, 498*f*
 - aortic dissection, 495–497, 496–497*f*
 - aortitis, 493–494
 - atherosclerosis, 493
 - blunt aortic injury, 494–495

- connective tissue disorders, 494
- Group-A streptococci (GAS) infection, 80
- Growing skull fracture, 687
- Gunshot wounds (GSWs), 689
- Gynecomastia, physiologic, 279

H

- Haller index, 414
- Hand flexor tenosynovitis, infected, 618
- Hand infections, 81–82
- Hand injuries
 - diagnosis of, 460
 - hand, functional anatomy and examination
 - bony anatomy, 459, 459*f*
 - extensor anatomy and examination, 454, 457, 458*f*
 - flexor anatomy and examination, 452, 454, 456–457*f*
 - hand and wrist, skeletal structure of, 452*f*
 - motor unit anatomy, 452
 - nerve anatomy and evaluation, 452, 453–456*f*
 - skeletal anatomy, 159*f*
 - terminology, 451–452, 451*f*
 - thumb opposition, 457
 - vascular anatomy, 459–460, 460*f*
 - treatment of
 - amputations, 463
 - deep-space infections, 465
 - felon, 464, 465*f*
 - fingertip injuries, 463
 - fractures of hand, 462–463, 462–463*f*
 - hand infections, 464
 - human bites, 465–466, 466*f*
 - paronychia, 464, 464*f*
 - soft tissue injuries, 460–462, 461–462*f*
 - tenosynovitis, 464–465, 465*f*
 - thermal injuries, 463–464
 - tumors of
 - arthritis, 466
 - compression neuropathy, 466–467
 - Dupuytren's disease, 466
 - ganglion cyst, 466

- giant cell tumor, 466
- malignant tumors, 466
- mucous cyst, 466

Hartmann's procedure, 224

HBO (hyperbaric oxygen therapy), 110

HCC. *See* Hepatocellular carcinoma (HCC)

Head injuries, 684–685

- acute subdural hemorrhage, 90^f
- anatomy and physiology of, 89–90
- cerebral perfusion pressure, 686
- in children, 420
- clinical evaluation of, 90–91, 90–91^f
- closed, 686–689, 687–688^f
- epidural hematoma, 90^f
- evaluation of acute injuries, 685
- intracranial pressure monitoring and control, 685–686, 686^t
- management of, 91
- and neck
 - branchial cleft cysts, 468
 - congenital ear deformities, 469
 - reconstruction, 472, 473
 - thyroglossal duct cyst, 468–469
- penetrating, 689
- scalp lacerations, 689
- signs of, 90
- traumatic cerebrospinal fluid leak, 689
- traumatic subarachnoid hemorrhage, 91^f

Hearing loss, 553–555, 553^t

Heart

- anatomy of, 479, 480^f
- antibiotic prophylaxis for prevention of bacterial endocarditis, 492–493, 493^t
- aortic valve disease, 490, 491^f
- cardiopulmonary bypass and myocardial protection, 482–484, 483^f
- function and assessment of, 479–482, 480–481^f, 482^t
- ischemic heart disease
 - clinical presentation and evaluation of, 484–486, 485–486^f
 - pathophysiology of, 484
 - treatment for, 486–490, 487–489^f
- mitral valve disease, 490–491
- transplantation

- complications of, 360–361
 - indications for, 360, 360*t*
 - operative considerations, 360, 361*f*
 - prognosis, 361
- Heartburn, 143
- Heart–lung transplantation, 361
 - tricuspid valve disease, 491
 - valve replacement prostheses, 491–492, 492*f*, 493*t*
 - valvular heart disease, 490
- Heinz bodies, 334, 341
- Heller myotomy, 160*f*, 161*f*
- Hemangioblastomas, 715
- Hemangioma, 207, 319–320, 416, 416*f*, 419, 438, 440–441, 576, 582
- Hematocrit (Hct), 47
- Hematoma
 - auricular, 556
 - contusions and intraparenchymal, 688–689
 - epidural, 90*f*, 688, 688*f*, 712
 - intraparenchymal, 688–689
 - subdural, 687–688, 687*f*
- Hemifacial spasm (HFS), 701
- Hemoglobin (Hgb), 47
- Hemoglobinopathies, 338
- Hemolytic anemia, 338–339, 339*t*
- Hemoptysis, 499, 572
- Hemorrhage, 88, 210
 - acute subdural, 90*f*
 - aneurysmal subarachnoid, 691–693, 692*f*
 - classification of, 88*t*
 - hypertensive, 690–691
 - intraparenchymal, 690–691, 691*f*
 - splenic, 99, 100*f*
 - traumatic subarachnoid, 91*f*
 - variceal. *See* Variceal bleeding
- Hemorrhagic shock
 - classes of, 48*t*
 - management of, 48
- Hemorrhoids, 236, 236*f*
 - clinical presentation and evaluation of, 236
 - internal, 237*t*

- treatment of, 236–237
- Hemostasis, primary, 69
- Hemostatic agents, 40
- Heparin, 655
 - infusion, 54
- Hepatic abscesses
 - amebic abscess, 323–324
 - hydatid cysts, 324, 325*f*
 - pyogenic abscess, 323
- Hepatic adenoma, 320–321, 320*f*
- Hepatic cysts
 - cystic neoplasms, 323
 - polycystic liver disease, 323, 323*f*
 - simple cysts, 323, 323*f*
- Hepatic dysfunction
 - perioperative management of patient with, 3–4, 3*t*
- Hepatic encephalopathy, 331
- Hepatic metastasis, 322–323
- Hepatic tumors
 - benign tumors
 - focal nodular hyperplasia, 320
 - hemangioma, 319–320
 - hepatic adenoma, 320–321, 320*f*
 - in children, 419
 - malignant tumors
 - cholangiocarcinoma, 322
 - hepatocellular carcinoma, 321–322, 321*f*, 322*t*
 - metastatic tumors, 322–323
- Hepatitis B, liver transplantation and, 332
- Hepatitis C, liver transplantation and, 332, 358
- Hepatoblastoma, 419
- Hepatocellular carcinoma (HCC), 321, 321*f*, 358
 - treatment for, 321–322, 322*t*
- Hepatocellular carcinoma, 419
- Hepatorenal syndrome, 60
- HER-2/*neu*, 287
- Hereditary nonpolyposis colon cancer (HNPCC), 231–232
- Hernias. *See also specific hernias*
 - adequate characterization of, 128
 - repair, 129*f*

- postoperative view after, 130*f*
 - surgical approach to, 134
- Heterograft (xenograft), 348, 433, 491
- Heterotopic human renal allograft, 354
- HFS (hemifacial spasm), 701
- Hiatal hernias, 157–158, 158*f*
- “Hibernating” myocardium, 486
- Hiccup, 144
- High-frequency oscillatory ventilation, 391
- High-voltage injury, 120
- Highly selective vagotomy, 178, 178*f*
- Hip dislocation, 598
- Hip fractures, 597–598, 597*f*
- Hirschsprung’s disease, 397*t*, 398–399, 399*f*
- Histocompatibility complex (HLA), 349
- HLA (histocompatibility complex), 349
- HNPCC (hereditary nonpolyposis colon cancer), 231–232
- Hoarseness, 571
- Hoffmann response, 682
- Hoffmann sign, 626
- Hoffman’s sign, 704
- Hollenhorst plaques, 532
- Homan’s sign, 537
- Homografts, 433, 491
- Hormonal rhinitis, 564
- Hormonal therapy
 - for breast cancer, 288–289
 - for cryptorchidism, 409
 - oncology and, 369
 - for prostate cancer, 641
- Hormone replacement therapy (HRT), for breast cancer, 280
- Horner’s syndrome, 417
- Horseshoe kidney, 643
- Hospital-acquired infections, 77
- Hospital-and pneumonia, 78–79
- Howell-Jolly bodies, 334, 341
- Howship-Romberg sign, 137
- HPA (hypothalamic-pituitary-adrenal), 5
- HPV (human papilloma virus), 367
- H-type fistula, 394*f*, 395

- Human bites, 431
 - in hand, 82, 465–466, 466*f*
- Human papilloma virus (HPV), 367
- “Hungry bone” syndrome, 304
- Hunner’s ulcer, 655
- Hutchinson’s freckle (Lentigo maligna melanoma), 375
- Hyaluronic acid, 476–477
- Hydatid cysts, 324, 325*f*
- Hydrocele, 670
 - clinical presentation and evaluation of, 406
 - embryology of, 406, 406*f*
 - formation, 132*f*
 - inguinal hernia *vs.*, 407*t*
 - pathophysiology of, 406, 406*f*
 - treatment for, 406–407
- Hydrocephalus, 698
- Hydrochloric acid secretion
 - acid suppression and mucosal protection, 168
 - cephalic phase, 167–168
 - endocrine-mediated acid suppression, 168
 - gastric mucosal protection, 168
 - gastric phase, 168
 - intestinal phase, 168
 - mechanisms of acid stimulation, 167
- Hydrocodone, 121, 121*t*
- Hydrocortisone, 305*t*
- Hydromorphone, 121*t*
- Hydronephrosis, 637
- Hyperacute rejection, after transplantation, 349–350
- Hyperadrenocorticism, 306
- Hyperamylasemia, 263*t*
- Hyperbaric oxygen therapy (HBO), 110
- Hypercalcemia, 18–19
 - differential diagnosis of, 301, 301*t*
 - treatment for, 302–303
- Hypercapnia, permissive, 393
- Hypercarbic failure, 56
- Hypercoagulable state, bleeding and, 42–43, 42*t*
- Hypercortisolism, 306
- Hyperglycemia, 62

- Hyperkalemia, 17–18
- Hypermagnesemia, 19
- Hypernatremia, 17
- Hyperparathyroidism, 628, 629*f*
 - primary. *See* Primary hyperparathyroidism (PHP)
 - secondary, 300–301, 301*f*
 - clinical presentation and evaluation of, 301–302, 301*t*, 302*f*
 - treatment for, 302–304, 303*t*
 - tertiary, 300–301, 301*f*
 - clinical presentation and evaluation of, 301–302, 301*t*, 302*f*
 - treatment for, 302–304, 303*t*
- Hyperphosphatemia, 20
- Hyperprolactinemia, 672
- Hypersplenism, 340–342, 340–341*t*
- Hypertension
 - hemorrhage, 690–691
 - pheochromocytoma and, 309
 - portal. *See* Portal hypertension
 - renovascular. *See* Renovascular hypertension
- Hyperthyroidism
 - Graves' disease
 - clinical presentation and evaluation of, 297, 297*t*
 - treatment for, 297
 - symptoms and signs of, 297*t*
 - toxic adenoma, 297
- Hypertonic liquid meals, 180
- Hypertonic saline solutions, 91
- Hypertrophic scars, 428, 430*f*
- Hypnosis, 121
- Hypocalcemia, 18–19
- Hypoglycemia, 272
- Hypokalemia, 17
- Hypomagnesemia, 19
- Hyponatremia, 16–17
- Hypoperfusion, 59
- Hypophosphatemia, 19–20
- Hypospadias, 667–668, 667*f*
- Hypotension, 419
 - age-specific, 105
 - after coronary artery bypass grafting, 488

- permissive, 517
- Hypothalamic–pituitary–adrenal (HPA) axis, 5
- Hypothalamus–pituitary–thyroid axis, 293*f*
- Hypothenar eminence, 451
- Hypothermia, in pediatrics, 105
- Hypothyroidism, 63
- Hypovolemia
 - common etiologies of, 48*t*
 - after coronary artery bypass grafting, 488
 - shock, 47–49
 - diagnosing, 47
 - signs and symptoms of, 47
- Hypoxia, 56, 419
- Hytrin (terazosin), 637

I

- IABP (intra-aortic balloon pump), 489, 489*f*
- Iatrogenic injuries to ureters, 649
- IBD (inflammatory bowel disease), 225
- Ibuprofen, 392
- ICH (intracerebral hemorrhage), 689
- ICU (intensive care unit), 56
- Idiopathic epilepsy, 701
- Idiopathic thrombocytopenic purpura. *See* Immune thrombocytopenia (ITP)
- IEM (ineffective esophageal motility), 160
- IFTA (Interstitial fibrosis with tubular atrophy), 350
- Ileoanal pouch anastomosis, 228*f*
- Ileocolic intussusception, 412, 412*f*
- Immune system, components of, 349
- Immune thrombocytopenia (ITP), 340
- Immunization, 432, 432*t*
- Immunology, 348–349
 - crossmatch, 349
 - immune system, components of, 349
 - immunologic events after transplantation, 349–350, 350*t*
 - immunosuppressive drug therapy, 350–351, 351*t*
 - pharmacologic agents, 352–353
- Immunosuppressive drug therapy, 350–351, 351*t*
- Impella catheter, 489, 489*f*
- Imperforate anus. *See* Anorectal malformations

- Impotency, erectile, 672–673
- Imuran (azathioprine), 351*t*, 352
- IMV (intermittent mandatory ventilation), 56
- In-toeing and out-toeing, 610–611, 610*f*, 611*f*, 612*f*
- Incarcerated hernia, 127, 407
- Incidental appendectomy, 213
- Incidentalomas, adrenal, 308
- Indirect calorimetry, 23
- Indirect inguinal hernia, 132
- Ineffective esophageal motility (IEM), 160
- Infected pancreatic necrosis, 265–266
- Infections. *See also specific infections*
 - mean arterial pressure, 65
 - mycotic, nasal and sinus, 566
 - sepsis, 65
 - surgical-site, 10
- Infertility, male, 671–672, 671*t*
- Infiltrating ductal carcinoma, 286
- Infiltrating lobular carcinoma, 287
- Inflammatory bowel disease (IBD), 225
- Inflammatory carcinoma, 287
- Inflammatory polyps, 231
- Informed consent, 6–7
- Infrainguinal arterial bypasses, 526*t*
- Ingestion of foreign body in children, 423–424, 423–424*f*
- Inguinal canal, 132
 - anatomy, 131–132
- Inguinal hernia, 134
 - clinical presentation and evaluation of, 406, 407*f*
 - embryology of, 406, 406*f*
 - hydrocele *vs.*, 407*t*
 - pathophysiology of, 406, 406*f*
 - treatment for, 406–407
- Inguinodynia, 136, 136*t*
- Inhalation injury, 112
- Injured child, evaluation of, 420
- Inosculation, 435
- Inspiratory:expiratory (I:E) ratio, 56–57
- Insulin hypersecretion, 272
- Insulinoma, 271–272, 310*t*, 311

- Integra, 433
- Intensive care unit (ICU), 56
- Intercostobrachial nerves, 278
- Intermittent mandatory ventilation (IMV), 56
- Internal capsule, 677
- Internal carotid stenosis, 532, 532^f
- Internal fixation devices, 591
- Internal hernia, 189
 - computed tomography scan, 189^f
- Internal inguinal ring, 132
- Internal jugular vein, 103
- Intersphincteric fistula tract (LIFT), 238
- Interstitial cystitis, 655
- Interstitial fibrosis with tubular atrophy (IFTA), 350
- Intertrochanteric hip fracture, 597^f
- “Interval” appendectomy, 411
- Intestinal atresia, 397^t
- Intestinal duplication, 397
- Intestinal obstruction, 210
- Intestinal transplantation
 - complications, 363
 - indications for, 362
 - operative considerations, 362–363
 - prognosis, 363
- Intra-abdominal abscesses, 411
- Intra-abdominal infections, 78
- Intra-aortic balloon pump (IABP), 489, 489^f
- Intracerebral hemorrhage (ICH), 689
- Intracranial pressure (ICP), 89–90, 680–681
 - increased, medical treatment of, 686^t
 - monitoring and control, 685–686
- Intractability, 177
- Intractable nausea, 128
- Intraductal carcinoma. *See* Ductal cancer *in situ* (DCIS)
- Intraductal papillary mucinous neoplasms (IPMNs), 274
- Intradural extramedullary spine tumors, 713–715
- Intramural leiomyoma, 163^f
- Intraoperative complications, bleeding and, 40
- Intraparenchymal hematomas,

688–689

Intraparenchymal hemorrhage (IPH), 690–691, 691*f*

Intraperitoneal urinary bladder rupture, 654, 654*f*

Intravaginal torsion, 669–670

Intravelar veloplasty, 468

Intravenous pyelography (IVP), 637

Intussusception

clinical presentation and evaluation of, 411–412, 412*f*

pathophysiology of, 411

prognosis of, 412

treatment for, 412

Invertogram, 400

Iodinated thyroglobulin, 292, 293*f*

IPH (intraparenchymal hemorrhage), 690–691, 691*f*

IPMNs (intraductal papillary mucinous neoplasms), 274

Irinotecan, 234

Iron deficiency, 188

Ischemic heart disease

diagnostic evaluation of, 485–486, 485–486*f*

history and physical examination of, 484–485

pathophysiology of, 484

treatment for

medical management, 486

percutaneous interventions, 486, 487*f*

surgical treatment, 487–490, 488–489*f*

Ischemic infarction, 690

Ischemic rest pain, 521

Islet cell transplantation, 358

Isograft, 348

Isotonic crystalloid fluid, 114

Isotonic extracellular deficits, 16

Isotonic intravenous fluids, 49

Isthmus, 292

Itching, 120–122

ITP (immune thrombocytopenia),

340

Ivor Lewis approach, 153

IVP (intravenous pyelography), 637

J

Jaundice, 247*f*, 269
 diagnostic evaluation of, 249
 neonatal. *See* Biliary atresia; Choledochal cyst
 obstructive, 270
Jejunal mucosa, 188
Jejunal reconstruction, 153
Jejunostomy tubes, 8
Jejunum, 153
Jessner's solution, 476
Juvenile nasopharyngeal angiofibroma, 563

K

Kanavel's signs, 464
Kaposi's sarcoma (KS), 384–385
Kasai portoenterostomy, 403–404
KDPI (Donor Profile Index) score, 347
Keloids, 428, 430*f*
Keratoacanthomas, 438, 440*f*
Keratinosis, 438
Ketamine, 121*t*
Ketoconazole, 306
Ki-67 Index, 274
Kidneys
 anatomy of, 641–642, 642*f*
 blood supply, 642, 643*f*
 congenital disorders, 643
 inflammatory diseases, 643–645
 injury, 100
 neoplasms, 645–646, 646*f*
 physiology of, 642
 transplantation
 complications of, 354–355, 354*t*, 355*f*
 dialysis, 353
 indications for, 353
 operative considerations, 353–354, 354*f*
 prognosis of, 356, 356*t*
Klatskin tumors, 253
Klinefelter's syndrome, 671
 trauma in, 642–643, 644*f*
 urinary stone disease, 646–647, 648*f*

Knee ligament sprains, 604–606
K-*ras* (Kirsten rat sarcoma), 268
KS (Kaposi's sarcoma), 384–385
Kussmaul's sign, 94

L

Lacerations, 430, 430*f*, 442
Lacrimal duct damage, 123
Lactulose, 331
Ladd's bands, 210
Ladd's procedure, 397
Large-bowel obstruction, 228
 clinical expression of, 228
 evaluation of, 228–229
 treatment of, 229
Laryngeal injuries, 103
Laryngitis, 574–575
Laryngomalacia, 573
Laryngoscopy, 103
Laryngotracheobronchitis, 574
Larynx
 anatomy, 570, 570*f*, 571*f*
 clinical presentation, diagnosis, and treatment
 benign neoplasms, 575–576
 blunt and penetrating trauma of the larynx, 574
 chronic lesions of the vocal folds, 575
 croup, 574
 epiglottitis, 574
 inflammatory conditions, 574
 laryngitis, 574–575
 malignant neoplasms, 576
 pediatric structural pathology of, 573
 subglottic stenosis, 574
 tracheal stenosis, 574
 vocal cord paralysis, 575, 575*f*
 evaluation of
 chronic cough, 571–572
 dysphagia, 573
 hemoptysis, 572
 hoarseness, 571

- odynophagia, 573
- stridor, 572–573, 572*f*, 573*t*
- physical examination, 571
- physiology, 570–571
- LAS (Lung Allocation Score), 361–362
- Lasègue maneuver, 623
- Laser-assisted skin resurfacing, 475
- Laser therapy, 156
- Lateral abdominal wall, 125
- Lateral epicondylitis (tennis elbow), 602
- Lateral neck masses, 414*t*, 415
- Lateral spinal cord syndrome, 705
- Latissimus dorsi myocutaneous flap, 436, 439*f*
- Lecithin, 243
- Lefort I fractures, 448, 449*f*
- Lefort II fractures, 448–449, 449*f*
- Lefort III fractures, 449–450, 449–450*f*
- Left ventricular end-diastolic pressure (LVEDP), 481
- Legg–Calvé–Perthes disease, 614
- Leiomyoma, 163*f*, 206
- Lentigo maligna melanoma (Hutchinson’s freckle), 375
- Leriche syndrome, 521
- Lethal triad, 44*f*
- Letrozole, 289
- Leucovorin, 234
- Leukemias, 341
- Leukocytes, 70
- Leukoplakia, 660, 661*t*
- Levofloxacin-based triple therapy, 175
- Lewis approach, 153
 - for esophageal resection, 154*f*
- LHRH (luteinizing hormone–releasing hormone), 641
- Lichtenstein repair, 133–134
- Lidocaine, 392*t*
- LIFT (intersphincteric fistula tract), 238
- Limb-threatening ischemia, 530
- Linea semilunaris, 125
- Lipids, nutrition requirements of, 24–25
- Lipodermatosclerosis, 535, 540, 542*f*
- Lipomas, 207, 715

Liver

anatomy of, 317, 318–319^f

disease

contraindications of elective surgery, 3^t

etiology of, 4

failure, complications of, 60

flow of blood and bile in, 319^f

injuries, 98, 98^t, 99^f, 317. *See also specific liver injuries*

physiology of, 317

transplantation

complications of, 359–360, 360^t

contraindications to, 332^t

end-stage liver disease and, 331–333

hepatocellular carcinoma and, 322

indications for, 358–359, 358^t

neonatal jaundice, 404

operative considerations, 359, 359^f

prognosis, 360

Living donor right hepatectomy, 359^f

Lobectomy, 295

Lobule, liver, 317

Local anesthetics, in children, 392^t

Lockjaw. *See* Tetanus

Loperamide, 183^t

Lorazepam, 121, 121^t

Low back pain, etiology of, 623

Low-grade astrocytoma, 693^f

Low-voltage injury, 119

Lower airway injuries, 111

Lower extremity reconstruction, 470–471

Lower gastrointestinal (GI) bleeding, 221

Lumbar puncture (LP), 683

Lumbar-sacral fracture dislocations, 708

Lumbar spine, 622–625, 624^f

Lumbar stenosis, 711

Lumbar strain (mechanical back pain), 623

Lumbrical muscle, anatomy and function of, 456^f, 457

Luminal tamponade, 327, 328^f

Lumpectomy, 288

Lund and Browder chart, 112, 113^f

Lung

- abscess, 501

- cancers, 503–504

 - analysis of survival, 508^t

 - diagnosis of, 504–505, 505^f

 - preoperative evaluation of, 505–506, 507^f

 - pulmonary resection, 507^t, 508

 - signs and symptoms of, 504^t

 - staging of, 506^f

 - treatment for, 506–507

- reduction surgery, 508

- transplantation

 - complications of, 362

 - indications for, 361–362, 362^t

 - operative considerations, 362

 - prognosis, 362

Lung abscess, 501

Lung Allocation Score (LAS), 361–362

Lung-protective ventilatory strategy, 57

Luschka's joints, 626

Luteinizing hormone–releasing hormone (LHRH), 641

LVEDP (left ventricular end-diastolic pressure), 481

Lyme disease, 621

Lymphangiomas, 582. *See also* Cystic hygromas

Lymphatic disorders, 544–546

Lymphatic drainage, 140, 146^f, 219

Lymphatic follicles, 211

Lymphedema, 545

Lymphedema praecox, 545

Lymphedema tarda, 545

Lymphoepithelial parotid cysts, 579

Lymphoid hyperplasia, 211

Lymphomas, 208–209, 299, 503

- and hypersplenism, 341

Lynch syndrome, 231–232

M

Macroadenomas, 697

Magnesium, 19

Magnetic resonance angiography (MRA)

- for cerebrovascular disease, 533, 533^f
- for chronic intestinal ischemia, 528
- for peripheral arterial occlusive disease, 523
- Magnetic resonance imaging (MRI), 283
 - for brain tumors, 693, 693–695^f
 - for Chiari malformation, 700^f
 - for cranial and cerebrovascular disease, 683, 684
 - for intradural intramedullary spine tumors, 715
 - for prostate cancer, 639
 - for spine and spinal cord disease, 705
 - of subacute subdural hematoma, 687^f
- Magnetic resonance spectroscopy (MRS), 684
- Maintenance fluid, 14
- Malaise, 122
- Malignant carcinoid syndrome, 208^f
- Malignant duodenal disease
 - adenocarcinoma of duodenum, 180
 - Zollinger-Ellison syndrome, 179
 - clinical presentation and evaluation, 179
 - traditional therapy for, 179–180
- Malignant gastric disease
 - adenocarcinoma of stomach, 172
 - classification of gastric adenocarcinoma, 172
 - clinical presentation and evaluation, 172–173
 - gastric lymphoma, 174
 - treatment, 173–174
- Malignant melanoma, 377
- Malignant tumors, 207, 466
- Mallet (baseball) finger, 461, 607, 608^f
- Mallory-Weiss syndrome, 172
- Malrotation, 210
- Mammary hyperplasia, 473^f
- Mammography, 282–283, 283^f
 - Breast Imaging Reporting and Data System Classification for, 283^t
- Mandibular fractures, 443^f
 - complications of, 445
 - evaluation of, 443–444
 - special cases, 445
 - treatment for, 444–445
- Mannitol, 91

- Marfan syndrome (MFS), 494
- Marginal ulcer, 188
- Marshall-Marchetti-Krantz procedure, 656, 656*f*
- Mass contractions, 219
- Massive facial swelling, 111
- Massive hemothorax, 94, 502
- Massive transfusion protocols (MTPs), 41
- Mastectomy, 288
 - for breast cancer recurrence, 289
 - for male breast cancer, 289
- Mastitis, 286
- Mastopexy, 470, 472
- Maturation phase (remodeling), wound healing, 70
- Maxillary fractures
 - Lefort I fractures, 448, 449*f*
 - Lefort II fractures, 448–449, 449*f*
 - Lefort III fractures, 449–450, 449–450*f*
- May-Thurner syndrome, 537, 537*f*
- Mayo Clinic study, 271
- McBurney's point, 211, 213
- MCC (Merkel cell carcinoma), 373–374
- McKeown procedure, 153
- McVay and Bassini repairs, 134
- Mechanical back pain (lumbar strain), 623
- Mechanical prostheses, 491
- Mechanical ventilation
 - for congenital diaphragmatic hernia, 393
 - for respiratory management, 390–391
- Meckel's diverticulum, 412
 - anatomy of, 209, 209*f*
 - clinical presentation and evaluation of, 209–210
 - differential diagnosis of, 210
 - malrotation, 210
 - pathophysiology of, 209
 - short bowel syndrome, 211
 - significance and incidence of, 209
 - treatment for, 210
- Meconium ileus, 397, 397*t*
- Meconium plug, 397*t*, 399

- Medial pectoral nerve, 278
- Median nerve, 452, 455*f*
 - muscles innervated by, 453*f*
- Mediastinal tumors, 502–503, 503*f*
- Medical management, for ischemic heart disease, 486
- Medical records, 7
- Medulla, 308–309
- Medullary carcinoma, 287
- Medullary thyroid carcinoma (MTC), 299, 311–312
- Meissner's plexuses, 217
- Melanoma
 - clinical and histopathologic characteristics of, 375–376, 375–376*f*
 - diagnosis of, 376
 - incidence and etiology of, 374–375, 374*f*
 - staging of, 377
 - treatment for, 377
- MELD (Model for End-Stage Liver Disease), 3, 324, 326, 329*t*, 332, 348
- Meleney gangrene, 123
- MEN 1. *See* Multiple endocrine neoplasia syndromes type 1 (MEN 1)
- MEN 2. *See* Multiple endocrine neoplasia syndromes type 2 (MEN 2)
- MEN2B. *See* Multiple endocrine neoplasia syndromes type 2B (MEN2B)
- Ménière's disease, 560
- Meningioma, 694*f*, 715
- Meningitis, 698
- Meniscal injury, 606–607, 607*f*
- Mental status examination, 681, 682*t*
- Merkel cell carcinoma (MCC), 373–374
- Mesenteric angiography, 225
- Mesenteric revascularization, 527
- Mesenteric venous occlusion, 529–530
- Mesenteric venous thrombosis, acute, 530
- Mesh repair, 128–129
- Meshed autografts, 117
- Mesorectum, 218
- Metabolic acidosis, 20–21
- Metabolic alkalosis, 21
- Metaphysis, 586
- Metastasis, 289
- Metastatic melanoma, 694*f*
- Metastatic tumor

- brain, 693–694
- hepatic, 322–323
- spine, 712–713, 714^f
- Methimazole, 297
- Methotrexate, 289
- Methylprednisolone, 352, 706
- Meticulous wound care, 118
- Metoclopramide, 183^t
- Metronidazole, 79^t, 213, 331
- Metyrapone, 306
- Meyer's loop, 676
- MFS (Marfan syndrome), 494
- MI (myocardial infarction), 53
- Microadenomas, 697
- Microphlebectomy, 540, 542^f
- Microtia, 469
- Microvascular surgery, flaps in, 436, 439, 440^f
- Micturition, 656
- Midazolam, 121, 121^t
- Middle mediastinum, 503
- Middleton's method, 335, 335^f
- Midesophageal diverticula, 161
- Midgut volvulus, 396, 396^t
- Midline neck masses, 414–415, 414^t, 415^f
- Midline ventral hernia, 130^f
- Midodrine, 330
- Mifepristone, 306
- Millard rotation-advancement method, 468, 468^f
- Milrinone, 54
- Minerals, nutrition requirements of, 26
 - nutrition requirements of, 26
- Mirizzi syndrome, 249
- Mitomycin-C, 659
- Mitral regurgitation, 490
- Mitral valve disease, 490–491
- Mixed oligo-astrocytomas, 695
- MLH1* genes, 232
- Model for End-Stage Liver Disease (MELD), 3, 324, 326, 329^t, 332, 348
- Moderate-sized ulcer, 170^f
- Modified Child-Pugh Classification, 324, 329^t, 332

Modified Child-Pugh classification, of variceal hemorrhage, 328, 329^t

MODS (multiple-organ dysfunction syndrome), 63

Monoclonal sera (OKT3), 351^t

Monocytes, 70

Morphine, 120–121, 392^t

Morphine sulfate, 121^t

Motor paralytic bladder, 658

Motor unit anatomy, 452

Movement disorders, 701–702

- hemifacial spasm, 701
- Parkinson's disease, 701–702

MPO. *See* Myopectineal orifice (MPO)

MRA. *See* Magnetic resonance angiography (MRA)

MRI. *See* Magnetic resonance imaging (MRI)

MRS (magnetic resonance spectroscopy), 684

MSH2 gene, 232

MSH6 gene, 232

MTC (medullary thyroid carcinoma), 299, 311–312

MTPs (massive transfusion protocols), 41

Mucocele, 214

Mucociliary dysfunction, 564–565

Mucosa, 141

Mucosal adenocarcinoma, 252

Mucosal biopsies, 181

Mucosal herniation, 222^f

Mucosal neuroma, 312

Mucous cyst, 466

Multiple endocrine neoplasia syndromes type 1 (MEN 1), 272, 309–310

- diagnosis of, 311
- duodenopancreatic neuroendocrine tumors, 310–311, 310^t
- other MEN1-associated tumors, 311
- pituitary tumors, 311
- primary hyperparathyroidism in, 310

Multiple endocrine neoplasia syndromes type 2 (MEN 2)

- medullary thyroid carcinoma, 311–312
- multiple endocrine neoplasia syndrome type 2B, 312–313
- pheochromocytoma, 312
- primary hyperparathyroidism, 312

Multiple endocrine neoplasia syndromes type 2B (MEN2B), 312–313

Multiple-organ dysfunction

- pathophysiology of, 64^f
- score, 64^t
- Multiple-organ dysfunction syndrome (MODS), 63
- Murphy sign, 244, 246, 248
- Muscle fascia, 129
- Muscularis propria, 141
- Musculoskeletal system
 - bone necrosis, 621–622, 622^f
 - evaluation and treatment for, 621–622
 - pathology of, 621
 - compartment syndrome, 600–601
 - degenerative diseases of the spine
 - anatomy and physiology of, 622–623, 622–623^f
 - cervical disk protrusion, 625–626, 625^t
 - cervical spine, 625–627
 - cervical spondylosis, 626
 - disk herniation, 623–624
 - low back pain, etiology of, 623
 - lumbar spine, 622–625, 624^f
 - lumbar strain (mechanical back pain), 623
 - pathophysiology, 623–625
 - rheumatoid arthritis of cervical spine, 626–627
 - spinal stenosis, 625
 - spondylolisthesis, 623
 - spondylolysis, 623
 - fractures
 - ankle, 599^f
 - Colles fracture, 595^f
 - complications of fracture healing, 594–595
 - description, 586
 - displacement, 587–588, 588^f
 - evaluation of patients with musculoskeletal trauma, 588–590
 - external fixation, 592, 594^t
 - fracture healing, stages of, 591^t
 - internal fixation, 591–592, 594^t
 - intertrochanteric hip fracture, 597^f
 - local complications, healing, 594
 - maintenance of reduction, 591–592, 593^f
 - pattern, 586–587, 586^f, 587^f
 - principles of fracture management, 590–591

- reduction, 591
- rehabilitation of function, 592–593
- Salter-Harris classification of growth plate fractures, 588
- site, 586, 586*f*
- subluxation, 585*f*
- systemic complications, healing, 594–595
- type, 586
- gait, 632–633
- infectious diseases
 - acute hematogenous osteomyelitis, 616–617
 - chronic osteomyelitis, 617
 - infected hand flexor tenosynovitis, 618
 - osteomyelitis, 616–617, 616*f*
 - septic arthritis, 617–618, 617*f*
- inflammatory diseases
 - osteoarthrosis, 618–620, 619*f*
 - other arthritides, 621
 - rheumatoid arthritis, 620–621, 620*f*
- injuries, common musculoskeletal
 - ankle injuries, 598–599, 599*f*
 - carpal scaphoid fracture, 595
 - distal radius fracture, 595–596
 - femoral shaft fractures, 598, 598*f*
 - hip dislocation, 598
 - hip fractures, 597–598, 597*f*
 - olecranon fracture, 596
 - pelvic fractures, 599, 600*f*
 - pulled elbow, 596
 - shaft fracture, tibia and fibular, 598
 - shoulder dislocation, 596–597, 597*f*
 - spinal fractures, 599
 - supracondylar humerus fracture, 596, 596*f*
- metabolic endocrine disorders
 - hyperparathyroidism, 628, 629*f*
 - osteomalacia, 627–628, 628*f*, 628*t*
 - osteoporosis, 627, 627*t*
 - Paget's disease, 628–629, 629*f*
- neoplasms of bone, 629–630, 630–631*t*
 - evaluation of, 630–632
 - osteogenic sarcoma, 632*f*

- treatment, 632
- pediatric problems, 610–615. *See also under* Pediatrics
- sports-related injuries
 - achilles tendon rupture, 608–609
 - acromioclavicular (shoulder) separation, 607
 - ankle sprains, 604, 604^f
 - boxer's fracture, 607–608
 - exercise compartment syndrome (shin splints), 603–604
 - gamekeeper's thumb, 607
 - knee ligament sprains, 604–606
 - lateral epicondylitis (tennis elbow), 602
 - mallet (baseball) finger, 607, 608^f
 - meniscal injury, 606–607, 607^f
 - myositis ossificans, 610, 610^f
 - patellar overload syndrome, 603
 - plantar fasciitis (calcaneal bursitis), 602–603
 - rotator cuff tendonitis (shoulder bursitis), 602, 603^f
 - sprains, 604–606
 - stress fractures, 601–602, 602^f
 - turf toe, 609–610
- subluxation and dislocation, joint
 - diagnosis and evaluation of, 595
 - treatment for, 595
- traumatic amputations and replantation, 600
- treatment
 - nonsurgical treatment, 625
 - surgical treatment, 625
- Mushroom poisoning, 333
- Mycophenolate mofetil (CellCept), 351^t, 352
- Mycophenolic acid (Myfortic), 351^t, 352
- Mycotic infections, nasal and sinus, 566
- Myeloid metaplasia, and hypersplenism, 341
- Myfortic (Mycophenolic acid), 351^t, 352
- Myocardial function, assessment of, 481, 482^t
- Myocardial infarction (MI), 53
- Myocardial perfusion imaging, 485, 485^f
- Myocardial protection, 482–484, 483^f
- Myocarditis, 53
- Myocutaneous flaps, 436, 439^f
- Myofibroblasts, 70

Myoglobinuria, subsequent, 104
Myopectineal orifice (MPO), 131, 131*f*
 hernias
 anatomy of, 131–132, 131–132*f*
 clinical considerations of, 133
 common postoperative issues, 134–136
 pubic inguinal pain syndrome, 136–137
 surgical approaches, 133–134, 134*f*
 types, 132–133
 patients with symptomatic, 133
 presentations of, 133
 schematic of, 131*f*
Myositis ossificans, 610, 610*f*
Myriad obesity-related diseases, 182
Myxopapillary ependymoma, 715

N

Nail, removal of, 81
Nasoenteric tubes, 8
Nasogastric tube (NG), 8, 89
 suctioning, 47
NEC. *See* Necrotizing enterocolitis (NEC)
Neck and salivary glands
 anatomy, 576–577, 577*f*, 578*f*
 clinical presentation, diagnosis, and treatment, 578–583
 benign cervical cysts, 580–581
 benign neoplasms, 582
 benign neoplasms of the salivary glands, 579
 branchial cleft anomalies, 581*t*
 cervical adenitis, 579–580
 granulomatous cervical adenitis, 580
 hemangioma, 582
 lymphangioma, 582
 malignant neoplasms of the salivary glands, 579
 malignant tumors, 582
 sialadenitis, acute and chronic, 578–579
 thyroglossal duct cysts, 580*f*, 581*t*
 evaluation of, 577–578
 nontender neck mass, 578
 tender neck mass, 578

- neck masses
 - lateral, 415
 - midline, 414–415, 415^f
 - types of, 414^t
- neck trauma, penetrating. *See* Penetrating injuries, neck
- neck, zones of, 102–103, 102^f
- physical examination of, 577
- physiology of, 577
- surgical airway, 583
 - cricothyrotomy, 583
 - tracheotomy, 583, 583^t
- Necrotizing enterocolitis (NEC)
 - clinical presentation and evaluation of, 401–402
 - pathophysiology of, 401
 - prognosis of, 403
 - treatment for, 402–403, 402^f
- Necrotizing fasciitis (Fournier’s gangrene), 123, 670
- Necrotizing otitis externa, 557
- Necrotizing soft-tissue infections (NSTIs), 79–80
- Neoadjuvant chemotherapy, 155–156
- Neoadjuvant therapy, 155–156
- Neointimal hyperplasia, 525
- Neomycin, 331
- Neonatal jaundice. *See* Biliary atresia; Choledochal cyst
- Neonatal surgical conditions. *See specific conditions*
- Neonatal thoracic mass lesions. *See* Esophageal atresia (EA); Tracheoesophageal fistula (TEF)
- Neonatal torticollis, 415
- Neoplasms, 645–646, 646^f
 - benign, 645
 - chest wall tumors, 502, 503^t
 - clinical presentation and evaluation of, 645
 - lung cancers, 503–504
 - analysis of survival, 508^t
 - complications after pulmonary resection, 508
 - diagnosis of, 504–505, 505^f
 - postoperative mortality rate after pulmonary resections for, 507^t
 - preoperative evaluation of, 505–506, 506–507^f
 - signs and symptoms, 504^t
 - treatment for, 506–507

- malignant
 - renal cell carcinoma, 645–646, 646*f*
 - transitional cell carcinoma, 646
- mediastinal tumors, 502–503, 503*f*
- Neoplastic cysts of liver. *See* Cystic neoplasms
- Neoral (cyclosporine), 351*t*, 352
- Neostigmine, 230
- Nephrectomy, 645–646
 - for nephroblastoma, 418
- Nephroblastoma
 - clinical presentation and evaluation of, 417, 418*f*
 - pathophysiology of, 417
 - prognosis for, 418
 - treatment for, 418
- Nephrostomy tubes, 9
- Nephrotoxic agents, 59
- Nerve anatomy and evaluation, of hand, 452, 453–456*f*
- NETs (neuroendocrine tumors),
 - 310–311, 310*t*
- Neuroblastoma, 417
- Neuroendocrine tumors (NETs),
 - 310–311, 310*t*
- Neurofibromas, 714–715
- Neurofibrosarcoma, 381*f*
- Neurogenic bladder dysfunction,
 - 656–657, 658*t*
 - classification of, 657–658
 - evaluation of, 658
 - treatment for, 658–659
- Neurogenic claudication, 704, 711
- Neurogenic shock, 51–52
- Neurogenic syndrome, 544
- Neurologic dysfunction
 - alcohol withdrawal syndrome, 63
 - brain death, 63
 - delirium, 63
 - sedation/analgesia, 63
 - traumatic brain injury (TBI), 63
- Neuropathic lesions, erectile dysfunction and, 672
- Neurosurgery. *See* Cranial and cerebrovascular disease; Spine and spinal cord disease

- Nevus, 438, 440*f*
- NG (nasogastric tube), 89
- NIH Consensus Development Conference, 185
- Nikolsky sign, 122
- Nipple discharge, 285–286
- Nipple-sparing mastectomy, 469
- Nipple–areola complex, reconstruction of, 469–470
- Nissan fundoplication procedure, 151*f*
- Nissen fundoplication, 150
- Nitrogen balance studies, nutrition and, 30–31
- Nodular melanoma, 375
- NOMI (nonocclusive mesenteric ischemia), 61
- Non-Hodgkin’s lymphoma, 341
- Nonalcoholic steatohepatitis, 358
- Nonbacterial prostatitis, 636
- Nonfunctional neuroendocrine tumors, 310–311, 310*t*
- Nongonococcal urethritis, 668
- Noninvasive positive pressure ventilation, 56
- Nonocclusive mesenteric ischemia (NOMI), 61
- Nonocclusive mesenteric ischemia, 529
- Nonseminomas, 670–671
- Nonsteroidal anti-inflammatory drugs (NSAIDs), 136, 169, 237
 - induced ulcers, 170
- Nontender neck mass, 578
- Norepinephrine, 305*t*, 489, 686
- Normal pressure hydrocephalus (NPH), 702
- Nose
 - anatomy, 561, 561*f*, 562*f*
 - clinical presentation, diagnosis, and treatment
 - acute sinusitis, 565
 - acute viral rhinitis, 564
 - allergic rhinitis, 564
 - bacterial rhinitis, 564
 - choanal atresia, 565
 - chronic sinusitis, 565–566
 - hormonal rhinitis, 564
 - mucociliary dysfunction, 564–565
 - nasal and septal deformity, 565
 - nasal and sinus mycotic infections, 566
 - nasal polyposis, 564–565

- rhinitis medicamentosa, 564
- evaluation of
 - epistaxis, 563
 - nasal congestion and obstruction, 563–564
 - rhinorrhea, 563
- and nasoethmoidal fractures
 - complications of, 448
 - evaluation of, 448
 - treatment for, 448
- physical examination, 563
- physiology, 561–563
- polyposis, 564–565
- reconstruction, 475–476, 476*f*
- Nosocomial infections
 - empyema, 78
 - hospital-and ventilator-associated pneumonia, 78–79
 - intra-abdominal infections, 78
 - postoperative fever, 77, 77*t*
 - surgical site infections, 77–78
 - urinary tract infections, 79
- NPH (normal pressure hydrocephalus), 702
- NSAIDs. *See* Nonsteroidal anti-inflammatory drugs (NSAIDs)
- NSTIs (necrotizing soft-tissue infections), 79–80
- Nulojix (belatacept), 351*t*, 353
- Nuss procedure, 414
- Nutrition
 - complications, therapy
 - refeeding syndrome, 34
 - transition from parenteral to enteral nutrition, 35
 - digestive tract surgery, concerns for, 35–36*t*, 36*f*
 - disturbances, 188
 - effectiveness
 - catabolism to anabolism switch, 29–30
 - nitrogen balance studies, 30–31
 - other biochemical parameters, 34
 - serum proteins, 31, 34
 - indirect calorimetry, 23
 - management in pediatric patients
 - enteral nutrition, 389–390, 390*t*
 - parenteral nutrition, 390

- metabolism, overview of
 - carbohydrates, 24
 - energy requirements, determining, 23–26
 - fluid and electrolytes, 25
 - impact of starvation and stress, 23
 - lipids, 24–25
 - proteins, 24
 - vitamins and minerals, 26
- resting metabolic rate, 23
- screening risks and impact on surgical complications, 26–28^t
- status, 26–28^t
- therapy, 28–29
- Nutritional therapy
 - enteral nutrition
 - advantages and disadvantages, 28–29
 - complications, 32–33^t
 - parenteral nutrition
 - advantages and disadvantages, 29
 - indications, 29
 - indications and contraindications of, 30^t
 - metabolic complications, 31^t
 - peripheral parenteral nutrition, 29
- O
- Oasis, 433
- Obesity, 128, 182–183, 242
 - behavioral modification, 185
 - classification of, 183–184
 - dietary intervention, 185
 - management, 184
 - multifactorial nature of, 183
 - pharmacotherapy, 185
 - physiology of appetite regulation, 183
 - surgical intervention, 185–187
 - surgical treatment of, 191
 - treatment, 184–185
 - treatment of, 185^t
- Obstructive jaundice, 246, 270
- Obstructive pyelonephritis, 647
- Obstructive shock, 52–53

- mechanical causes of, 52
- Obstructive sleep apnea, 569
- Obturator hernia, 137*f*
 - diagnosis of, 137
- Occult adrenal insufficiency, 309
- Octreotide, 273
- Odynophagia, 143, 573
- Off-pump coronary artery bypass surgery (OPCAB), 487
- Older child, surgical conditions in. *See specific conditions*
- Olecranon fracture, 596
- Olfaction, 681
- Oligodendrogliomas, 695–696
- OME (otitis media with effusion), 558
- Omeprazole, 403
- Omphalocele
 - clinical presentation of, 404, 404*f*
 - embryology of, 404
 - pathophysiology of, 404
 - prognosis of, 405
 - treatment for, 404–405
- Oncology, 365–385. *See also* Skin, malignant diseases; Soft tissue, malignant diseases
 - cancer biology, 365
 - diagnosis of
 - additional aids to, 367
 - biopsy, 366–367
 - imaging techniques, 367
 - laboratory evaluations, 367
 - sampling techniques, 367
 - epidemiology of, 365
 - etiology of cancer, 365, 366*t*
 - management of
 - cancer therapies, 369–370
 - chemotherapy, 368–369
 - hormonal therapy, 369
 - photodynamic therapy, 369
 - prevention, 370
 - radiation therapy, 369
 - role of surgery, 368
 - risk assessment of, 365
 - screening, 365, 367*t*

- staging and grading, 367–368, 368*t*
- Ondansetron, 122
- OPCAB (off-pump coronary artery bypass surgery), 487
- Open book pelvic fracture, 101, 101*f*
- Open cricothyroidotomy, 87, 88*f*
- Open fracture, 586
- Open pneumothorax, 93, 502
- Open skull fractures, 689
- Operative care and monitoring, in pediatrics, 391–392
- Operative management, 6–9
 - deep vein thrombosis prophylaxis, 9
 - documentation
 - notes, 7–8
 - physician's orders, 8, 8*t*
 - informed consent, 6–7
 - pain management, 9
 - tubes and drains
 - gastrointestinal tract tubes, 8
 - respiratory tract tubes, 9
 - surgical drains, 9
 - urinary tract tubes, 9
 - wound care, 9
- Operative mortality rate, 178*t*
- Ophthalmologic consultation, 122
- OPLL (Ossification of the posterior longitudinal ligament), 711
- Opposition of thumb, 457
- OPSI (overwhelming postsplenectomy infection), 337, 342
- Oral cavity and pharynx
 - anatomy of, 566, 567*f*
 - clinical presentation, diagnosis, and treatment
 - acute and chronic pharyngitis or stomatitis, 568
 - congenital anomalies, 569
 - neoplasms, 569–570
 - obstructive sleep apnea and snoring, 569
 - tonsillectomy, 568*t*
 - evaluation of
 - dysphagia, 567–568
 - snoring and sleep disturbance, 567
 - sore throat, 567
 - physical examination, 567

- physiology, 566–567
- Orbital blow-out fractures, 446
 - evaluation of, 447, 447*f*
 - treatment for, 447–448
- Orchidopexy, for cryptorchidism, 409, 409*f*
- Orchitis, 136
- Organ and tissue donation, 345–347, 345*f*
 - brain function, criteria to determine cessation, 346, 346*t*
 - contraindications to, 347
 - donor management, 348
 - laboratory studies used to determine acceptability of, 348*t*
 - organ and tissue allocation, 348
 - organ preservation, 348
 - U.S. transplants by organ and donor type, 346*t*
- Orthotopic graft, 348–349
- Orthotopic human cardiac allograft, 361*f*
- Osgood-Schlatter disease, 614
- Osler-Weber-Rendu syndrome, 207
- Ossification of the posterior longitudinal ligament (OPLL), 711
- Osteoarthritis, 618–620, 619*f*
- Osteogenic sarcoma, 632*f*
- Osteomalacia, 627–628, 628*f*, 628*t*
- Osteomeatal complex, 561
- Osteomyelitis, 82, 616–617, 616*f*, 715–716
- Osteoporosis, 627, 627*t*
- Ostomies, 128
- Otalgia, 555, 555*t*
- Otitis externa, 556–558
- Otitis media, 558–559, 558*t*, 559*t*
- Otitis media with effusion (OME), 558
- Otolaryngology. *See* Ear; Larynx; Neck and salivary glands; Nose; Oral cavity and pharynx
- Otorrhea, 555–556
- Otosclerosis, 559
- “Overactive” detrusor, 657
- Overweight. *See also* Obesity
 - treatment of, 185*t*
- Overwhelming postsplenectomy infection (OPSI), 337, 342
- Oxaliplatin, 234
- Oxcarbazepine, 716–717
- Oxybutynin (Ditropan), 656

Oxycodone, 121, 121*t*
Oxygen saturation, 56
Oxygen supply to heart, 484

P

PA (primary aldosteronism), 306–307
Packed red blood cells (PRBCs), 40
Paclitaxel, 289
PAD. *See* Peripheral arterial occlusive disease (PAD)
Paget-Schroetter syndrome, 544
Paget's disease, 287, 628–629, 629*f*
Pain
 breast, 284
 management, in pediatrics, 392,
 392*t*
 radicular, 704
 treatment of, 9, 120–122
 trigeminal neuralgia, 716–717
Pancreas, 99–100
 abscess, 262*t*
 adenocarcinoma, 268
 anatomy of, 257*f*
 embryology and ductal, 257–258, 258*f*, 259*f*
 cystic lesions, 274, 274*t*
 cyst fluid aspiration and biopsy, 274*t*
 divisum, 257, 259*f*
 and islet cell transplantation
 indications for, 356
 islet cell transplantation, 358
 operative considerations, 356–358, 357*f*
 mass, algorithm for the evaluation of, 269*f*
 neoplasms
 adjuvant and neoadjuvant treatment for pancreatic cancer, 271
 adjuvant strategies, 271
 clinical presentation and evaluation, 269, 269*f*
 computed tomography scan, 269*f*
 evaluation of, 269
 general considerations, 268, 268*t*
 genetic mutations associated with pancreatic cancer, 268, 268*t*
 laparoscopy, 271

- neoadjuvant therapy, 271
- prognosis, 271
- signs and symptoms of pancreatic carcinoma, 269*f*
- superior mesenteric vein, 269*f*
- treatment, 270–271
- tumors, 253
- pancreatic vascular anatomy and innervation
 - arterial blood supply, 258–260
 - innervation, 260
 - venous drainage, 260
- pathophysiology of
 - acute pancreatitis, 262–267
 - chronic pancreatitis, 267–268
 - pancreatic cystic lesions, 274, 274*t*
 - pancreatic neoplasms, 268–271
 - pancreatic neuroendocrine tumors, 271–274
- physiology of
 - endocrine, 261
 - exocrine, 260
- transplants, 356, 357*f*
- Pancreatic gland, 257, 257*f*
- Pancreatic necrosis, 262*t*
- Pancreatic neuroendocrine tumors (pNETs), 271, 271*t*
 - classification of, 274*t*
 - evaluation of, 273
 - gastrinoma, 272–273
 - glucagonomas, 273
 - insulinoma, 271–272
 - somatostatinomas, 273
 - staging and prognosis, 274
 - treatment of, 273–274
 - VIPomas, 273
- Pancreaticoduodenectomy, 270, 270*f*
- Pancreatitis, 250
 - acute
 - Atlanta Classification definition of, 262
 - clinical presentation and evaluation, 262–263
 - complications of, 265
 - computed tomography scan, 266*f*
 - definition of, 262, 262*t*

- etiology of, 262, 263^t
- grading systems for the severity of pancreatitis, 264, 264^t
- infected pancreatic necrosis, 265–266
- mechanical causes of, 262
- peripancreatic fluid collections and pseudocysts, 266–267
- prognosis of, 263–264
- Ranson's criteria, 264^t
- systemic complications, 265^t, 266
- treatment for, 263–264
- biliary, 250
- chronic
 - clinical presentation and evaluation, 267
 - computed tomography scan, 267, 267^f
 - drainage procedures, 268
 - etiology of, 267
 - imaging studies for, 267, 267^f
 - magnetic resonance cholangiopancreatography, 267, 267^f
 - resectional procedures, 268
 - surgical options for, 268
 - symptom of, 267
 - treatment, 267–268
- gallstone, 265
- Panel-reactive antibody (PRA), 349
- Panfacial fractures, 450, 451^f
- Papillary carcinoma, 298
- Pappenheimer bodies, 334, 341
- Paralysis, 129
- Paranasal sinuses. *See* Nose
- Paraphimosis, 663, 663^f
- Paraplegia, 417
- Parastomal hernias, 127
- Parasympathetic innervation, 217
- Parathyroid cancer, 303
- Parathyroid glands
 - anatomy and morphology of, 300
 - physiology and pathophysiology of
 - primary hyperparathyroidism, 300
 - secondary hyperparathyroidism, 300–304, 301–302^f, 301^t, 303^t
 - tertiary hyperparathyroidism, 300–304, 301–302^f, 301^t, 303^t

Parathyroid hormone (PTH), 300–302, 302^f

Parathyroidectomy, 303

- criteria for, 303^t

Paravertebral sulci, 503

Parenteral analgesics, 248

Parenteral nutrition (PN), 29, 390. *See also* Peripheral parenteral nutrition (PPN)

- advantages and disadvantages, 29
- indications, 29
- metabolic complications, 31^t

Parietal cell vagotomy, 178, 178^f

Parkinson's disease, 701–702

Parkland formula, for burns, 421

Paronychia, 81, 464, 464^f

Parotid gland, 577

Parotid gland, anatomy of, 442^f

Partial blunt dissection, 155^f

Partial penectomy, for penile cancers, 661, 661^f

Partial-thickness burns, 109

Partial-thickness injuries, 109^f

Passive tubes, 9

Patellar overload syndrome, 603

Pathologic fracture, 586

PCI (percutaneous coronary intervention), 54

PCNSL (Primary Central Nervous System Lymphoma), 696

PCWP (pulmonary capillary wedge pressure), 479, 481

PDE-5 inhibitors, for erectile dysfunction, 672

PE. *See* Pulmonary embolism (PE)

Pectoralis major myocutaneous flap, 472, 473^f

Pectus carinatum, 413–414

Pectus excavatum, 413–414, 414^f

Pedialyte, 409

Pediatrics

- hernia, 132
- musculoskeletal problems
 - angular limb deformities, 611
 - bowlegs and knock-knees, 611
 - congenital club foot, 614–615
 - developmental dysplasia of the hip, 613–614, 613^f
 - flat feet, 611–613
 - in-toeing and out-toeing, 610–611, 610^f, 611^f, 612^f

- Legg-Calvé-Perthes disease, 614
- lower limb torsion, 610–611, 610*f*, 611*f*, 612*f*
- Osgood-Schlatter disease, 614
- scoliosis, 615
- slipped capital femoral epiphysis, 614, 615*f*
- neonatal surgical conditions, 392–393
 - abdominal wall defects, 404–405, 404–405*f*
 - anorectal malformations, 399–401, 400–401*f*
 - circumcision, 405
 - congenital diaphragmatic hernia, 393–394, 393*f*
 - congenital gastrointestinal obstruction, 395–399, 396–397*t*, 396*f*, 398–399*f*
 - necrotizing enterocolitis, 401–403, 402*f*
 - neonatal jaundice, 403–404
 - neonatal thoracic mass lesions, 394–395, 394*f*
 - short-bowel syndrome, 403
- older child, surgical conditions in
 - acute abdomen, 410
 - appendicitis, 410–411, 411*f*
 - chest wall deformities, 413–414, 414*f*
 - cryptorchidism, 408–409, 408–409*f*
 - gastroesophageal reflux, 413
 - gastrointestinal bleeding, 413
 - inguinal hernia and hydrocele, 406–407, 406*f*, 407*t*
 - intussusception, 411–412, 412*f*
 - Meckel's diverticulum, 412
 - neck masses, 414–415, 414*t*, 415*f*
 - pyloric stenosis, 409, 410*f*
 - umbilical hernia, 407–408
 - vascular tumors, 415–416, 416*f*
- perioperative management of
 - emotional support, 392
 - fluids and electrolytes, 388*f*, 388–389, 388*t*
 - nutrition, 389–390, 390*t*
 - operative care and monitoring, 391–392
 - postoperative care and pain management, 392, 392*t*
 - preoperative evaluation and preparation, 391, 391*t*
 - respiratory management, 390–391
- trauma
 - abdominal injuries, 420–421, 421*f*
 - burns, 421, 422*f*

- care, adults *vs.* children, 419–420
- chest injuries, 420
- child abuse, 421, 423^t
- foreign body aspiration and ingestion, 421–424, 423–424^f
- head injuries, 420
- injured child, evaluation of, 420
- regulatory consideration and resource allocation, 425
- urinary tract injuries, 421
- tumors, 416–417
 - hepatic tumors, 419
 - nephroblastoma (Wilms' tumor), 417–418, 418^f
 - neuroblastoma, 417
 - rhabdomyosarcoma, 419
 - teratomas, 418–419, 418^f
- Pedicle jejunal graft, 153
- PEEP (positive end-expiratory pressure), 56, 110
- PEG (percutaneous endoscopic gastrostomy) tubes, 8
- Pelvic fractures, 101–102, 101^f, 599, 600^f
- Peña operation, 401
- Penetrating injuries
 - abdomen, 97–98, 97^f
 - cardiac, 94, 94^f
 - head, 689
 - neck, 102–103, 103^f
 - aerodigestive tract injury, 103
 - spinal cord injury, 103
 - vascular injury, 103
 - penis, 659
- Penicillin, 443
- Penis
 - acquired disorders, 662–663, 662–663^f
 - anatomy of, 659, 660^f
 - circumcision and dorsal slit, 663–664, 663^f
 - malignant diseases, 660–662, 661^f
 - trauma in, 659–660
- Penrose drains. *See* Passive tubes
- Peptic ulcer disease (PUD), 169
- Percutaneous coronary intervention (PCI), 54
- Percutaneous endoscopic gastrostomy (PEG) tubes, 8
- Percutaneous transluminal angioplasty (PTA), 523–525

- Percutaneous transluminal coronary angioplasty (PTCA), 486, 487*f*
- Perforated mucoceles, 214
- Perforated ulcer, 176, 176*f*
- Perforator vessels, 125
- Perfusion/oxygen delivery, 47
- Pericardiocentesis, 420
- Perihilar tumors, 253
- Perineal reconstruction, 472
- Perioperative antibiotics, for surgical infection prevention, 76–77, 76–77*t*
- Perioperative evaluation
 - cardiac evaluation, 2
 - preoperative screening tests and consultations, 1–2
 - pulmonary evaluation, 2
- Perioperative management
 - adrenal insufficiency, 5
 - diabetes, 4–5
 - fluids and electrolytes, 14–15
 - geriatrics, 6
 - hepatic dysfunction, 3–4, 3*t*
 - pregnancy, 5–6
 - renal dysfunction, 2–3
 - safety and, 11–12
- Perioperative venous thromboembolism, 128
- Peripheral aneurysms, 519–520
- Peripheral arterial occlusive disease (PAD)
 - clinical presentation of, 521–522
 - diagnostic imaging in vascular disorders, 523, 523*f*
 - endovascular therapy for, 523–525, 524*f*
 - evaluation of, 522–523, 522*f*
 - medical management of, 523
 - physiology of, 520–521, 521*f*
 - surgical management of, 526*f*, 526–527, 526*t*
- Peripheral parenteral nutrition (PPN), 29
- Perirectal abscess, 81
- Peristalsis, 160–161
- Peritoneal irritation, signs of, 211
- Peritoneal venous shunts, 331
- Peritonitis
 - acute, 82–83, 83*f*
 - classic signs and symptoms of, 188

- Persistent urachal remnants, 652
- Personal violence, elderly, 105
- Peutz-Jeghers syndrome, 179, 268
- Peyronie's disease, 663
- Pharyngitis or stomatitis, acute and chronic, 568
- Pharynx. *See* Oral cavity and pharynx
- Phenol (carbolic acid)–croton oil peels, 476
- Phenoxybenzamine, 309, 312
- Phenylephrine, 662
- Pheochromocytoma (PHEO), 308–309, 312
- Phimosis, 405, 662–663
- Phosphodiesterase inhibitors, 489
- Phosphorus, 19–20
- Photodynamic therapy, 156
 - oncology and, 369
- PHP. *See* Primary hyperparathyroidism (PHP)
- Physician's orders, 8, 8*t*
- PI-RAD (Prostate Imaging—Reporting and Data System), 639
- Pierre-Robin sequence, 468
- Pigeon breast. *See* Pectus carinatum
- Piggyback, 359
- Pigment stones, 243
- Pituitary adenomas, 697
- Pituitary tumors, 311
- Plantar fasciitis (calcaneal bursitis), 602–603
- Plasmatic imbibition, 434
- Plastibell, 663
- Plastic surgery
 - acquired deformities
 - abdominal wall reconstruction, 471–472
 - head and neck reconstruction, 472, 473*f*
 - lower extremity reconstruction, 470–471
 - perineal reconstruction, 472
 - postmastectomy breast reconstruction, 469–470, 470*f*
 - pressure sore reconstruction, 471, 472*f*
 - aesthetic surgery
 - aging face, surgery, 474–477, 475–476*f*
 - body-contouring surgery, 472–474, 473–474*f*
 - benign skin lesions management
 - lesions, types of, 438, 440–441, 440*f*

- techniques for excision, 441
- congenital defects
 - cleft lip and palate, 467–468, 468*f*
 - head and neck anomalies, 468–469
 - of the hand, 467, 467*f*
- facial trauma
 - emergency care, 441
 - facial fractures. *See* Facial fractures
 - soft tissue defects, 441–442, 442*f*
- hand surgery, 450–451. *See also* Hand injuries
- large wounds reconstruction and tissue defects, 432*f*
 - flaps, 435–438, 436–440*f*
 - skin grafts, 432–435, 434–435*f*
- skin structure, 427, 428*f*
- wound healing, 427–428, 428–430*f*
 - contaminated wounds, 431
 - suture material, 429
 - wound management, 431–432, 432*t*
 - wounds, types and treatment, 429–431, 430*f*
- Platelet-inhibiting drugs, 40
- Platform posturography, 556
- Plavix (clopidogrel), 40, 43–44, 533
- Pleural effusion, 78, 500, 500*t*
- Plummer-Vinson syndrome, 151
- Plummer's disease, 298
- PMNs (polymorphonuclear leukocytes), 69, 69*f*
- PMS2* gene, 232
- PN. *See* Parenteral nutrition (PN)
- pNETs. *See* Pancreatic neuroendocrine tumors (pNETs)
- Pneumatosis intestinalis, 402, 402*f*
- Pneumonia, 118, 143
- Pneumothorax (PTX), 52–53, 391, 501
 - left, after penetrating chest injury, 95, 95*f*
 - open, 93, 502
 - tension, 93, 502
- Politano-Leadbetter technique, 651
- Poly-L-lactic acid, 476–477
- Polyclonal sera antithymocyte globulin (thymoglobulin), 351*t*, 352
- Polycystic liver disease, 323, 323*f*
- Polymorphonuclear leukocytes (PMNs), 69, 69*f*

- Polyps, 232*f*
 - colorectal, 230–231, 231*f*
 - clinical presentation and evaluation of, 231
 - detected during colonoscopy, 231*f*
 - treatment of, 231
- Polyvalent pneumococcal polysaccharide vaccines, 342
- Popliteal artery aneurysms, 519
- Port wine stain, 416
- Porta hepatis, anatomy of, 243*f*
- Portal circulation, anatomy of, 325, 326*f*
- Portal hypertension
 - ascites and, 330–331
 - causes of, 324, 327*t*
 - computed tomography angiography for, 329*f*
 - defined, 324
 - hepatic encephalopathy and, 331
 - and hypersplenism, 341
 - surgery in, 324, 326
 - variceal bleeding and
 - cessation of, 326–327
 - endoscopic therapy for, 327, 330*f*
 - luminal tamponade, 327, 328*f*
 - pharmacologic therapy for, 327
 - prevention of, 328–330, 329*t*, 329*f*
 - prognosis of, 230
 - transjugular intrahepatic portosystemic shunt, 327–328
- Portal systemic collateralization, sites of, 324, 328*f*
- Portal systemic shunts, 331
- Positive end-expiratory pressure (PEEP), 56, 110
- Postconcussive syndrome, 687
- Posterior fossa, 677, 678
- Posterior mediastinum, 503
- Posterior spinal cord syndrome, 705
- Posterior urethral valves, 666, 667*f*
- Postgastrectomy complications
 - afferent loop obstruction, 181
 - alkaline reflux gastritis, 181–182
 - blind loop syndrome, 181
 - early dumping syndrome, 180

- gastric atony, 182
- late dumping syndrome, 180–181
- marginal and recurrent ulcer disease, 182
- metabolic disturbances, 182
- postvagotomy diarrhea, 181
- useful medications related to syndromes, 183*t*
- Postherpetic neuralgia, 716
- Postmastectomy breast reconstruction, 469–470, 470*f*
- Postoperative bleeding, 41, 188
- Postoperative care, in pediatrics, 392
- Postoperative complications
 - atelectasis, 9–10
 - fever, 10–11, 77, 77*t*
 - surgical-site infection, 10
 - surgical wound failure, 10
- Posttraumatic arthritis, 594
- Posttraumatic nasal deformity, 475–476, 476*f*
- Postvagotomy diarrhea, 181
- Postvoid residual (PVR), 637, 649
- Potassium, 14
- Potts disease, 715
- Poupart's ligament, 131
- PPN (peripheral parenteral nutrition), 29
- PRA (panel-reactive antibody), 349
- PRBCs (packed red blood cells), 40
- Precursor ductal lesions, 268
- Prednisone, 352, 494
- Pregnancy
 - perioperative management of, 5–6
 - trauma in, 104–105
- Premalignant lesions, 660
- Preoperative evaluation and preparation, in pediatrics, 391, 391*t*
- Preoperative nutritional counseling, 184
- Preoperative screening tests and consultations, 1–2
- Preservation of organs, 348
- Pressure sore reconstruction, 471, 472*f*
- Pressure support ventilation (PSV), 56
- Pretransplantation crossmatch test, 349
- Priapism, 662, 662*f*

- Primary aldosteronism (PA), 306–307
- Primary Central Nervous System Lymphoma (PCNSL), 696
- Primary hyperparathyroidism (PHP), 300
 - in multiple endocrine neoplasia syndromes type 1, 310
 - in multiple endocrine neoplasia syndromes type 2, 312
- Primary lymphedema, 545
- Primary survey
 - evaluation of injured child, 420
 - trauma
 - airway, 87, 88^f
 - breathing, 87
 - circulation, 88, 88^t
 - disability, 88–89, 89^t
 - exposure, 89
 - life-threatening injuries detected during, 93–94, 94^f
- Probiotics, for hepatic encephalopathy, 331
- Processus vaginalis, 669
- Progesterone, 305^t
- Prograf (tacrolimus), 351^t, 352
- Prolactinoma, 697
- Proliferative phase, wound healing, 70
- Prophylactic cholecystectomy, 251
- Prophylactic mastectomy, 281
- Prophylaxis, deep vein thrombosis, 537–538
- Propofol, 121^t
- Propranolol, 298
- Propylthiouracil, 297
- Proscar (finasteride), 637
- Prostate
 - anatomy and physiology, 635, 635–636^f
 - benign prostatic hyperplasia, 636–638
 - cancer
 - digital rectal examination of, 638, 638^f
 - epidemiology of, 638
 - magnetic resonance imaging, 639
 - prostate biopsy, 639
 - prostate-specific antigen testing, 638–639
 - staging of, 639–640, 640^f
 - transrectal ultrasonography, 369^f, 639
 - treatment for, 640–641, 641^f

- tumor grade, 639
- difficulty in passage of the catheter, 673, 674*f*
- malignant diseases, 638–641
- prostatitis
 - acute prostatitis, 635–636
 - chronic prostatitis, 636
 - nonbacterial prostatitis, 636
- Prostate Imaging—Reporting and Data System (PI-RAD), 639
- Prostate-specific antigen (PSA), 637–639
- Prosthetic graft, 516, 518*f*
- Proteins
 - energy malnutrition, 188
 - nutrition requirements of, 24
- Proton-pump inhibitors, 273
- Proximal gastric vagotomy, 182
- Proximal mesenteric artery balloon angioplasty and stenting, 527
- Pruritus, 122
- PSA (prostate-specific antigen), 637–639
- Pseudoaneurysm, 494, 514
- Pseudocyst, acute, 262*t*
- Pseudoephedrine, 672
- Psoas abscess, 83, 83*f*
- Psoas sign, 212
- PSV (pressure support ventilation), 56
- Psychogenic factors, erectile dysfunction and, 672
- PTA (percutaneous transluminal angioplasty), 523–525
- PTCA (percutaneous transluminal coronary angioplasty), 486, 487*f*
- PTH (parathyroid hormone), 300–302, 302*f*
- PTX. *See* Pneumothorax (PTX)
- Pubic inguinal pain syndrome, 136–137
- Puboprostatic ligaments, 649
- PUD (peptic ulcer disease), 169
- Pulled elbow, 596
- Pulmonary capillary wedge pressure (PCWP), 479, 481
- Pulmonary embolism (PE), 52
 - clinical presentation of, 538, 539*t*
 - diagnosis of, 539
 - prevention of, 538–539
 - treatment for, 539
- Pulmonary function, aging and, 106

Pulmonary resection, 506–507
 complications after, 508
 postoperative mortality rate after, 507*t*
Pulmonary sequestration, 394
Pulmonary system, evaluation of, 2
Pure-tone audiometry, 553
PVR (postvoid residual), 637, 649
Pyelonephritis, 643–644
Pyloric stenosis, 396*t*, 409, 410*f*
Pyogenic abscess, 323
Pyramidal fracture, 448

R

Radial nerve, 452, 456*f*
 muscles innervated by, 454*f*
Radiation therapy, 156
 for breast cancer, 288, 289
 larynx and, 576
 for neuroblastoma, 418
 oncology and, 369
 for penile cancers, 661–662
Radical retropubic prostatectomy, 640, 641*f*
Radicular pain, 704
Radiessse, 477
Radionuclide biliary scanning, 246
Radionuclide scans
 for bone, 639, 640*f*
 for Graves' disease, 297
 for spleen, 337
 for thyroid, 295
Raloxifene, 281
Random-pattern skin flap, 435, 436*f*
Ranitidine, 403
Rapaflo (silodosin), 637
Rapamune (Rapamycin; Sirolimus), 351*t*, 352
Raynaud's syndrome, 543–544
Raz procedure, 656
RCC (renal cell carcinoma), 645–646, 646*f*
Rebound tenderness, 249
Recombinant factor VIIa (rVIIa), 41

- Reconstructive surgery, 119
- Rectal prolapse (procidentia), 235
 - clinical presentation and evaluation of, 236
 - treatment of, 236
- Rectal valves, 218
- Rectum
 - adenocarcinoma of, 232*f*
 - anatomy of, 218–219
 - anoscope, 220*f*
 - blood supply of, 217*f*
 - cancer, 233*t*, 234
 - evaluation, 220–221
 - normal anatomy of, 218*f*
- Rectus diastasis, 127, 127*f*
- Recurrent ulcer disease, 182
- Red blood cells, transfusion of, 43–44, 45*t*
 - clinical use of activated recombinant factor VII, 44
 - platelets, 43–44
 - triggers, 43
- Reducible hernias, 127
- Reduction mammoplasty, 472
- Refeeding syndrome, 34
- Reflex uninhibited bladder, 657–658
- Refractory bleeding, 176
- Regional lymphadenectomy, 252–253
- Renal artery stenosis, 528
- Renal cell carcinoma (RCC), 645–646, 646*f*
- Renal dosing, 60
- Renal duplex ultrasonography, 528
- Renal dysfunction, 60
 - elderly, 106
 - perioperative management of patient with, 2–3
- Renal failure
 - acute
 - ascites and, 330
 - workup and management of, 62*f*
- Renovascular hypertension, 529*f*
 - diagnosis of, 528–529
 - treatment for, 529
- Replaced right hepatic artery, 258

- Repriza, 433
- Respiratory acidosis, 20
- Respiratory alkalosis, 21
- Respiratory failure
 - interventions, 56
 - mechanical ventilation, 56–57
 - prevention and respiratory monitoring, 56
 - weaning, 56–57
- Respiratory management, in pediatric patients, 390–391
- Respiratory tract tubes, 9
- Resting metabolic rate (RMR), 23
- Resuscitation
 - end points of, 65
 - with sodium chloride solutions, 49
- Rete pegs, 427
- Retractile testes, 669
- Retrograde ejaculation, 672
- Retrograde urethrography
 - for bladder trauma, 653, 653*f*
 - bulbar urethral stricture, 666, 666*f*
 - for trauma in urethra, 664, 665*f*
- Retropharyngeal space, 157*f*
- Reynold pentad, 82, 249
- Rh typing, 105
- Rhabdomyolysis, 104, 120
- Rhabdomyosarcoma, 419
- Rheumatoid arthritis, 620–621, 620*f*
- Rhinitis medicamentosa, 564
- Rhinoplasty, 472, 475–476, 476*f*
- Rhinorrhea, 563
- Rib fractures, 96
- Rifaximin, 331
- Rinne’s test, 682
- Risk–benefit analysis, 127
- Rituximab (Rituxan), 351*t*, 353
- RMR (resting metabolic rate), 23
- RNYGB (Roux-en-Y gastric bypass), 187, 187*f*
- Robotic prostatectomy, 641
- Rotator cuff tendonitis (shoulder bursitis), 602, 603*f*
- Roto-Rest bed, 708

Roux-en-Y gastric bypass (RNYGB), 181, 182, 187, 187*f*
Roux limb measures, 186
Rovsing's sign, 211–212
rVIIa (recombinant factor VIIa), 41

S

Saccular atherosclerotic aneurysm, 514, 515*f*
Sacrococcygeal teratoma, 418, 418*f*
Salivary glands. *See* Neck and salivary glands
Salter-Harris classification of growth plate fractures, 588
Sandimmune (cyclosporine), 351*t*, 352
Saphenous ligation, 540
Sarcoma
 clinical presentation of, 378
 deep, 381, 381*f*
 diagnosis and staging, 378–380
 incidence and etiology, 378
 management of distant disease, 382
 management of local recurrence,
 382
 pelvic, 382*f*
 prognosis, 382–383
 retroperitoneal sarcoma, 381–382, 381*f*, 382*f*
 superficial, 380, 381*f*
 of thigh, 381*f*
 treatment, 380
SBO. *See* Small bowel obstruction (SBO)
SBP (spontaneous bacterial peritonitis), 60, 330
SBS (short-bowel syndrome), 211, 403
Scalp lacerations, 689
Scaphoid, 595
SCC (squamous cell carcinoma), 370–371, 371*f*, 373, 373*f*
 clinical and histopathologic characteristics, 373
 prognosis, 373
 treatment, 373
SCIWORA (spinal cord injury without any radiographic abnormality), 93
Scoliosis, 615
Scrotal Infections, 670
Seborrheic keratosis, 438
Secondary survey

- evaluation of injured child, 420
- trauma, 89
 - potentially severe injuries detected during, 94–96, 95–98^f
- Secretions, 56
- Sedation/analgesia, 63
- Segmental motor innervation, by spinal cord, 93^t
- Seldinger technique, 523
- Selective estrogen receptor modulators, 302
- Selenium, 72
- Semen analysis, 671, 671^t
- Semilunar ligament, 125
- Seminomas, 670–671
- Sengstaken-Blakemore tube, 327, 328^f
- Sensorineural hearing loss, 559
- Sensory neurogenic bladder, 658
- Sepsis, 123
- Septic arthritis, 617–618, 617^f
- Septic shock, 49–51
 - common laboratory study findings in, 51^t
 - definition of, 49
 - diagnosis of, 50
 - fluid management, 50–51
 - fluid resuscitation and vasopressor, 51
 - management of, 50
 - mechanical ventilation, 51
 - renal replacement therapy, 51
 - Sequential Organ Failure Assessment, 50
 - systemic inflammation, 49, 49^t
 - therapy, 50
- Sequential organ failure assessment (SOFA) score, 50^t
- Seroma, 130, 131^f
- Serous cystadenomas, 274
- Serum calcium. *See* Hypocalcemia
- Serum cortisol levels, 62
- Serum creatinine levels, 60
- Serum potassium. *See* Hypokalemia
- Serum proteins, nutrition and, 31, 34
- Severe pulmonary hypertension (PH), 52
- Severe toxic epidermal necrolysis, 122^f
- Sexually transmitted diseases

- bacterial infections of, 239
 - viral infections of, 239–240
- Shaft fracture, tibia and fibular, 598
- Shin splints (exercise compartment syndrome), 603–604
- Shock
 - cardiogenic. *See* Cardiogenic shock
 - defined, 88
 - distributive. *See* Distributive shock
 - hemodynamic profiles of, 48*t*
 - hypovolemic, 47–49
 - obstructive. *See* Obstructive shock
 - septic. *See* Septic shock
 - vasodilatory, 482
- Short-bowel syndrome (SBS), 211, 403
- Short-gut syndrome, 362
- Shoulder bursitis (rotator cuff tendonitis), 602, 603*f*
- Shoulder dislocation, 596–597, 597*f*
- SIADH (syndrome of inappropriate antidiuretic hormone secretion), 686
- Sialadenitis, acute and chronic, 578–579
- Sickle cell anemia, 662
- Sickle cell disease, 338
- SICU (surgical intensive care unit), 56, 65
- Sigmoid diverticulosis, 223*f*
- Sildenafil, 672
- Silicone catheter, 390
- Silodosin (Rapaflo), 637
- Silver-containing dressings, 120
- Simulect (basiliximab), 351*t*, 353
- Single-contrast barium enema, 220, 220*f*
- Single-incision laparoscopic surgery, for appendicitis, 411
- Singultus, 144
- Sinuses, 415
- Sinusitis, acute, 565
- Sipple syndrome. *See* Multiple endocrine neoplasia syndromes type 2 (MEN 2)
- Sirolimus (Rapamune), 351*t*, 352
- “Sit-up” maneuver, 136
- Sjögren’s syndrome, 579
- Skin
 - anatomy of, 108*f*
 - benign skin lesions management

- lesions, types of, 438, 440–441, 440*f*
 - techniques for excision, 441
- erythema, 223
- grafts, 71, 116–117, 117*f*, 432–433
 - healing, 434–435
 - initial placement of split-thickness, 71*f*
 - species classification, 433
 - thickness classification, 433–434, 434–435*f*
- infections, 79–80, 80*t*
- malignant diseases
 - basal cell carcinoma, 370–373, 370–371*f*
 - melanoma, 374–376*f*, 375–377
 - Merkel cell carcinoma, 373–374
 - squamous cell carcinoma, 370–371, 371*f*, 373, 373*f*
- structure of, 427, 428*f*
- Skin-sparing mastectomy, 469
- Skull fractures
 - closed, 687
 - open, 689
- Sleep disturbance, 567
- Slipped capital femoral epiphysis, 614, 615*f*
- SMA (superior mesenteric artery), 217, 258
- Small bowel gastrointestinal stromal tumor, 206, 206*f*
- Small bowel obstruction (SBO), 137, 193
 - abdominal radiograph, 198*f*
 - clinical presentation and evaluation history, 195–196
 - complication of, 195, 199
 - computed topography scan, 197*f*
 - differential diagnosis, 197–198
 - etiology of, 193–194
 - examination, 196
 - intraluminal causes, 194–195
 - intrinsic causes, 194
 - laboratory data, 197
 - mechanical, 196*f*
 - operative photograph of, 194*f*
 - pathophysiology, 195
 - radiographic studies, 196–197
 - treatment, 198–199
- Small bowel tumors, 206

- adenocarcinomas, 207
- benign tumors, 206–207
- carcinoid tumors, 207–208
- gastrointestinal stromal tumors, 209
- lymphoma, 208–209
- malignant tumors, 207
- Small bowel volvulus, 210
- Small intestine
 - congenital anomaly of, 209
 - injury, 100
 - obstruction, 397–398, 399*f*
- Small left colon syndrome, 399
- Smoking, 72
- SMV (superior mesenteric vein), 257
- Snoring, 567, 569
- Sodium, 16–17
 - fluids and electrolytes, 14
- Soft tissue
 - defects, facial trauma, 441–442, 442*f*
 - fillers, 476–477
 - infections, 79–80, 80*t*
 - injuries, hand, treatment of, 460–462, 461–462*f*
 - malignant diseases, 379*f*
 - dermatofibrosarcoma protuberans, 383, 384*f*
 - desmoid (aggressive fibromatosis), 383–384, 384*f*
 - gastrointestinal stromal tumor, 383, 383*f*
 - Kaposi's sarcoma, 384–385
 - sarcoma. *See* Sarcoma
- Solitary pulmonary nodule, 499–500, 500*f*
- Somatostatin, 183*t*, 273, 327, 403
- Somatostatinomas, 273, 310*t*, 311
- Sore throat, 567
- Spastic esophageal disorders, 160
- Speech reception threshold (SRT), 553
- Spermatocele, 670
- Spherocytosis, hereditary, 338
- Sphincterotomy, 658
- Spigelian hernia, 126*f*
- Spinal cord injury without any radiographic abnormality (SCIWORA), 93
- Spinal cord syndrome, 704–705

- Spinal stenosis, 625, 704
- Spine and spinal cord disease
 - anatomy and physiology, 702–704, 703^f
 - arteriovenous malformations, 711–712
 - degenerative spine disease, 623^f
 - cervical stenosis, 710–711
 - disc degeneration and herniation, 708–710, 709^f, 710^t
 - disk herniation, 623–624
 - foraminal compression syndrome, 710
 - low back pain, etiology of, 623
 - lumbar spine, 622–625, 624^f
 - lumbar stenosis, 711
 - lumbar strain (mechanical back pain), 623
 - pathophysiology, 623–625
 - spinal stenosis, 625
 - spondylolisthesis, 623, 711
 - spondylolysis, 623, 711
 - evaluation of
 - anterior spinal cord syndrome, 704–705
 - cauda equina *vs.* conus medullaris syndrome, 705
 - central spinal cord syndrome, 705
 - lateral spinal cord syndrome, 705
 - neuroimaging, 705
 - posterior spinal cord syndrome, 705
 - fractures, 599
 - infection
 - epidural abscess, 716
 - osteomyelitis and discitis, 715–716
 - injury, 91–93, 93^t, 103
 - stroke, 712
 - trauma, 705
 - evaluation of, 706, 706^t
 - spinal cord injury sequelae, 708
 - spine fractures, 706–708, 707^f
 - stabilization of, 706
 - tumors, 716^f
 - primary spine tumors, 713–715
 - secondary (metastatic) extradural tumors, 712–713, 714^f
 - vascular spine disease
 - epidural hematoma, 712

- spinal cord AVM and dural arteriovenous fistula, 711–712
 - spinal cord stroke, 712
- Spironolactone, 330
- Spleen
 - anatomy and physiology of, 333, 333*f*, 335*f*
 - arterial supply to, 334*f*
 - bimanual palpation of, 335*f*
 - disorders
 - diagnostic considerations of, 335–337
 - surgical disorders, 337–341
 - function disorders
 - hemolytic anemia, 338–339, 339*t*
 - hypersplenism, 340–341, 340*t*
 - splenomegaly, classification of, 338*t*
 - thrombocytopenia, 339–340, 339*t*
 - injury, 99, 99–100*f*, 99*t*
 - potential sites of, 335*f*
 - role of, 333–335
 - splenectomy
 - consequences and complications, 341–342
 - indications for, 337*t*
 - trauma, 337–338
- Splenectomy
 - hematologic changes, 341
 - in hemolytic anemias, 338, 339*t*
 - immune consequences, 342
 - indications for, 337, 337*t*
 - for non-Hodgkin's lymphoma, 341
 - other complications, 342
 - in thrombocytopenia, 339
- Splenic vein thrombosis, 341
- Splinting
 - of fracture, 104
 - for hand fracture, 463
- Split-thickness skin graft, 433, 434*f*
 - vs.* full-thickness skin graft, 435*f*
- Spondylolisthesis, 623, 711
- Spondylolysis, 623, 711
- Spontaneous bacterial peritonitis (SBP), 60, 330
- Sports hernia, 136

- Sprains, 604–606
- Spring-loaded silo, 404, 405*f*
- Squamous cell carcinoma (SCC), 370–371, 371*f*, 373, 373*f*, 660–662, 661*f*
 - clinical and histopathologic characteristics, 373
 - prognosis, 373
 - recurrent, 473*f*
 - treatment, 373
- SRMD (stress-related mucosal disease), 61, 66
- SRT (speech reception threshold), 553
- SSIs. *See* Surgical site infections (SSIs)
- “Stab” phlebectomy, 540, 542*f*
- Staghorn stones, 647
- Stamey cystourethropexy, 656, 657*f*
- Starvation and stress, nutrition and, 23
- Stensen’s duct, 442*f*
- Stents, 156
- Stereotactic aspiration, 699
- Stereotactic biopsy, 693, 695*f*
- Stereotactic radiosurgery, 691
- Steroids, 164, 351*t*
 - for hemangiomas, 416
 - for immunosuppression, 352
 - for spinal cord injury, 103
- Stevens–Johnson syndrome (SJS), 122
- Stomach, 168*f*
 - adenocarcinoma of, 172
 - anatomy of, 167
 - duodenal bicarbonate secretion, 168
 - hydrochloric acid secretion
 - acid suppression and mucosal protection, 168
 - cephalic phase, 167–168
 - endocrine-mediated acid suppression, 168
 - gastric mucosal protection, 168
 - gastric phase, 168
 - intestinal phase, 168
 - mechanisms of acid stimulation, 167
 - vitamin B₁₂ (Cobalamin) absorption, 168
- Stomas, 221
- Strattice, 433
- Stress fractures, 586, 601–602, 602*f*

- Stress gastritis, 171–172
- Stress-related mucosal disease (SRMD), 61, 66
- Stress urinary incontinence, 655–656
- Stricture, 188
- Stridor, 572–573, 572*f*, 573*t*
- “Stripping” of saphenous vein, 540
- Stroke, 689
 - cerebrovascular Insufficiency and, 530
 - spinal cord, 712
- Struvite stones, 647
- “Stunned” myocardium, 486
- Subarachnoid hemorrhage, aneurysmal, 691–693, 692*f*
- Subclavian steal syndrome, 534, 534*f*
- Subclavian vein thrombosis, 544, 545*f*
- Subdural empyema, 698–699
- Subdural hematoma, 684, 687–688, 687*f*
- Subglottic stenosis, 574
- Subintimal recanalization, 524
- Subluxation, 585*f*, 595
- Submucosa, 141
- Subungual abscess, 81
- Sucralfate, 183*t*
- Suction-assisted lipectomy, 474
- SUDD (symptomatic uncomplicated diverticular disease), 222
- Sulfamylon, 117
- Sunburn, 374
- Superficial partial-thickness burns, 109*f*
- Superficial spreading melanoma, 375
- Superficial vein thrombosis (SVT), 535–536
- Superior mesenteric arterial collaterals, 260
- Superior mesenteric artery (SMA), 217, 258
- Superior mesenteric vein (SMV), 257
- Suppurative cholangitis, acute, 249
- Supracondylar humerus fracture, 596, 596*f*
- Supratentorial space, 676
- Surface immunoglobulins, 349
- Surgical critical care
 - acute kidney injury, 59–60
 - cardiovascular failure, 57–59
 - end points of resuscitation, 65

- endocrine dysfunction, 61–63
- ethical issues, 66
- gastrointestinal function, 61
- infectious diseases, 65
- liver failure, 60
- neurologic dysfunction, 63
- preventing complications in SICU, 65
- respiratory failure, 56–57
- systemic inflammatory response syndrome, 63–65

Surgical drains, 9

Surgical endocrinology

- adrenal glands. *See also specific diseases*
 - anatomy of, 304, 304*f*
 - physiology of, 304–306, 305*t*
- parathyroid glands
 - anatomy and morphology of, 300
 - physiology and pathophysiology of, 300–304
- thyroid gland
 - anatomy of, 292, 292*f*
 - pathophysiology of, 293–299
 - physiology of, 292–293, 293*f*

Surgical infection

- community-acquired infections
 - acute peritonitis, 82–83, 83*f*
 - biliary tract infections, 82
 - breast abscess, 81
 - foot infections, 82
 - hand infections, 81–82
 - perirectal abscess, 81
 - skin and soft-tissue infections, 79–80, 80*t*
 - tetanus, 80–81, 81*t*
- defined, 75
- nosocomial infections
 - empyema, 78
 - hospital-and ventilator-associated pneumonia, 78–79
 - intra-abdominal infections, 78
 - postoperative fever, 77, 77*t*
 - surgical site infections, 77–78
 - urinary tract infections, 79
- pathogenesis of, 75

- prevention of
 - mechanical preparation, 75–76
 - perioperative antibiotics, 76–77, 76–77^t
 - risk factors increasing, 75^t
 - systemic factors affecting host response to, 75
- Surgical intensive care unit (SICU), 56, 65
 - ethics, 66
 - preventing complications in, 65
- Surgical resection, for Graves' disease, 297
- Surgical shock
 - cardiogenic shock, 53–54
 - definitions of, 47
 - description of, 47
 - distributive shock, 49–52
 - hypovolemic shock, 47–49
 - diagnosing, 47
 - signs and symptoms of, 47
 - obstructive shock, 52–53
 - pathophysiology, 47
- Surgical site infections (SSIs), 10, 77–78, 130. *See also* Surgical infection
 - deep, 78
 - organ-space, 78
 - superficial, 78
- Surgical wounds. *See* Wounds, surgical
 - failure, 10
- Surgisis Biodesign, 433
- Suture material, wound, 429
- SVR (systematic vascular resistance), 47
- SVT (superficial vein thrombosis), 535–536
- Swan–Ganz catheter, 479, 480
- Swedish obese subjects study, 191
- Symblepharon, 123
- Symptomatic gallstones, 249
- Symptomatic hernias, 127
- Symptomatic uncomplicated diverticular disease (SUDD), 222
- Syndactyly, 467, 467^f
- Syndrome of inappropriate antidiuretic hormone secretion (SIADH), 686
- Syringomyelia, 700
- Systematic vascular resistance (SVR), 47
- Systemic disease, lower extremity reconstruction and, 471

Systemic inflammatory response syndrome (SIRS), 63–65, 63–64*t*, 64*f*, 263

Systolic blood pressure (SBP), 47

T

T cells, 349

T3 (triiodothyronine), 292

T4 (thyroxine), 292

TA (takayasu arteritis), 494

Tachypnea, 56

Tacrolimus (FK-506, Prograf), 351*t*, 352

Tadalafil, 672

Takayasu arteritis (TA), 494

Talipes equinovarus varus, 614–615

Tamoxifen, 281, 284, 288, 289, 290

Tamponade

acute, 53

cardiac, 94

luminal, 327, 328*f*

Tamsulosin (Flomax), 637

Tangential excision, 116–117

TAP (transversus abdominis plane), 128

Tap tests, 702

TAVR (transcatheter aortic valve replacement), 490, 491*f*, 492

Taxanes, 289

side effects of, 290

TB. *See* Tuberculosis (TB)

TBI (traumatic brain injury), 63

TBW (total body water), 14

TCA (trichloroacetic acid), 476

Tearing, 520

Technetium-labeled red blood cell scanning, 221

TEE (transesophageal echocardiography), 496, 497*f*

TEF. *See* Tracheoesophageal fistula (TEF)

Temporal artery biopsy, 494

Temporal bone fractures, 557*f*

Temporal-mandibular joint syndrome, 716

TEN. *See* Toxic epidermal necrolysis (TEN)

mortality from, 122

systemic therapies for, 122

Tender neck mass, 578

- Tenia coli, 216
- Tennis elbow (lateral epicondylitis), 602
- Tenosynovitis, 464–465, 465*f*
- Tension pneumothorax, 93, 502
- Tensor fasciae latae myocutaneous flap, 472*f*
- Tentorium, 676
- Tentorium cerebelli, 90
- Teratomas, 418–419, 418*f*
- Terazosin (Hytrin), 637
- Testes
 - congenital disorders, 669–670
 - embryology and anatomy of, 668–669, 668*f*
 - malignant diseases, 670–671
 - scrotal infections, 670
 - trauma in, 670
- Testicular abnormalities, 669
- Testicular cord torsion, 669
- Tetanus, 80–81, 81*t*
- Tetanus immunoglobulin (TIG), 80
- TEVAR (thoracic endovascular aortic repair), 497, 497*f*
- Thalassemias, 338
- Thayer-Martin medium, 668
- Thermal injuries, 463–464
- Thermoregulatory mechanisms, elderly, 106
- Thiamine deficiency, 188
- Thionamides, 297
- Thiotepa, 659
- Third-degree burns, 120
- Third-space fluid
 - loss, 388–389
- Thompson test, 609, 609*f*
- Thoracic cavity
 - anatomy of, 498–499
 - clinical presentation and evaluation of, 499
 - pathophysiology of, 499
 - physiology of, 499
 - treatment for
 - empyema, 501, 502*f*
 - hemoptysis, 499
 - lung abscess, 501

- lung reduction surgery, 508
- neoplasms, 502–508, 503–504^t, 503^f, 505–507^f, 507–508^t
- pleural effusion, 500, 500^t
- pneumothorax, 501
- solitary pulmonary nodule, 499–500, 500^f
- thoracoscopic surgery, 508–509, 508^f
- trauma, 501–502

Thoracic compression and burst fractures, 708

Thoracic endovascular aortic repair (TEVAR), 497, 497^f

Thoracic esophageal injury, 157

Thoracic injury

- ED thoracotomy, 96
- life-threatening injuries detected during primary survey, 93–94, 94^f
- potentially severe injuries detected during secondary survey, 94–96, 95–98^f

Thoracic outlet syndrome (TOS), 544

- anatomic causes of, 544, 544^f
- aneurysm of subclavian artery, 544, 545^f
- subclavian vein thrombosis, 544, 545^f

Thoracodorsal nerve, 278

Thoracolumbar junction chance fractures, 708

Thoracolumbar junction compression, 708

Thoracoplasty, 501

Thoracoscopic surgery, 508–509, 508^f

Thrombocytopenia, 339–340, 339^t

Thrombolysis, 683–684

Thrombosed external hemorrhoids, 237

Thrombotic thrombocytopenic purpura (TTP), 340

Thyroglobulin, iodinated, 292, 293^f

Thyroglossal duct cyst, 415, 415^f, 468–469, 580^f

Thyroid carcinoma

- anaplastic carcinoma, 299
- follicular carcinoma, 298–299
- lymphoma, 299
- medullary carcinoma, 299
- papillary carcinoma, 298

Thyroid disorders, 62–63

Thyroid gland

- anatomy of, 292, 292^f
- masses, 415
- pathophysiology of

- hyperthyroidism, 296–298, 297*t*
- thyroid carcinoma, 298–299
- thyroid nodule, 293–296, 294*f*, 296*f*
- physiology of, 292–293, 293*f*
- Thyroid nodule
 - Bethesda system categories of, 294–295, 295*t*
 - clinical presentation and evaluation of, 293–295, 294*f*
 - treatment of, 295–296, 296*f*
- Thyroid-stimulating hormone (TSH), 62–63, 292–293, 294
- Thyroidectomy, for medullary thyroid carcinoma, 312
- Thyrotropin receptor autoantibodies (TRAb), 297
- Thyrotropin-releasing hormone (TRH), 292–293
- Thyroxine (T4), 292
- TIA (transient ischemic attacks), 689–690
- Tibial occlusive disease, 520
- TIG (tetanus immunoglobulin), 80
- Tinel's sign, 467
- Tinnitus, 555, 555*t*
- TIPS (transjugular intrahepatic portosystemic shunt), 327–328
- Tissue expansion, 435, 438*f*
- Tissue perfusion, determinants of, 47
- Tissue repairs, 134
- Tissue sampling techniques, for breast, 283
- TNM (tumor-node-metastasis), 234*t*, 639
- Tonsillectomy, 568*t*
- Torcula, 680
- TOS. *See* Thoracic outlet syndrome (TOS)
- Total body surface area (TBSA), 112
- Total body water (TBW), 14
- Total extraperitoneal (TEP) approach, 134
- Total parenteral nutrition (TPN), 211
- Total thyroidectomy, 295
- Toxic adenoma, 297
- Toxic epidermal necrolysis (TEN), 122
 - mortality from, 122
 - systemic therapies for, 122
- TPN (total parenteral nutrition), 211
- TRAb (Thyrotropin receptor autoantibodies), 297
- Tracheal intubation, 56
- Tracheal stenosis, 574

- Tracheoesophageal fistula (TEF), 394^f
 - clinical presentation and evaluation of, 395
 - complications of, 395
 - pathophysiology of, 395
 - prognosis of, 395
 - treatment for, 395
- Tracheomalacia, 395, 573
- Tracheotomy, 583, 583^t
- TRALI (transfusion-related acute lung injury), 45
- TRAM (transverse rectus abdominis myocutaneous) flap, 470, 470^f
- Transabdominal preperitoneal (TAPP) approach, 134
- Transcatheter aortic valve replacement (TAVR), 490, 491^f, 492
- Transesophageal echocardiography (TEE), 496, 497^f
- Transfusion-related acute lung injury (TRALI), 45
- Transhiatal esophagectomy, 155^f
- Transient ischemic attacks (TIAs), 689–690
- Transitional cell carcinoma, 646
- Transjugular intrahepatic portosystemic shunt (TIPS), 327–328
- Transplantation
 - bone marrow, 417
 - bowel, 362–363
 - end-stage renal disease and kidney transplantation
 - complications of, 354–355, 354^t, 355^f
 - dialysis, 353
 - indications for, 353
 - operative considerations, 353–354, 354^f
 - prognosis of, 356, 356^t
 - heart
 - complications of, 360–361
 - indications for, 360, 360^t
 - operative considerations, 360, 361^f
 - prognosis, 361
 - heart–lung, 361
 - immunology, 348–349
 - crossmatch, 349
 - immune system, components of, 349
 - immunologic events after transplantation, 349–350, 350^t
 - immunosuppressive drug therapy, 350–351, 351^t
 - pharmacologic agents, 352–353
 - intestinal

- complications, 363
 - indications for, 362
 - operative considerations, 362–363
 - prognosis, 363
- liver
 - complications of, 359–360, 360*t*
 - indications for, 358–359, 358*t*
 - operative considerations, 359, 359*f*
 - prognosis, 360
- lung
 - complications of, 362
 - indications for, 361–362, 362*t*
 - operative considerations, 362
 - prognosis, 362
- organ and tissue donation, 345–347, 345*f*, 346*t*, 348*t*
 - donor management, 348
 - organ and tissue allocation, 348
 - organ preservation, 348
- pancreas and islet cell
 - indications for, 356
 - islet cell transplantation, 358
 - operative considerations, 356–358, 357*f*
- vascularized composite allograft transplantation, 363
- Transrectal ultrasonography (TRUS), 369*f*, 639
- Transudative pleural fluid, 500, 500*t*
- Transurethral microwave thermotherapy, 638
- Transurethral needle ablation, 638
- Transurethral prostatectomy (TURP), 637–638
- Transvaginal “sling” procedure, 656
- Transversalis fascia, 125
- Transverse rectus abdominis myocutaneous (TRAM) flap, 470, 470*f*
- Transversus abdominis plane (TAP), 128
- Trastuzumab, 289–290
- Trauma
 - abdominal compartment syndrome, 101
 - abdominal injury
 - adjunctive diagnostic tools, 97, 97–98*f*
 - anatomic considerations of, 96
 - background of, 96

- initial evaluation of, 96–97, 97*f*
- operative care, 97–98
- in bladder
 - evaluation of, 653–654, 653–654*f*
 - treatment for, 654
- in children
 - abdominal injuries, 420–421, 421*f*
 - burns, 421, 422*f*
 - care, adults *vs.* children, 419–420
 - chest injuries, 420
 - child abuse, 421, 423*t*
 - foreign body aspiration and ingestion, 421–424, 423–424*f*
 - head injuries, 420
 - injured child, evaluation of, 420
 - regulatory consideration and resource allocation, 425
 - urinary tract injuries, 421
- colon, 100–101
- damage control, 101
- diaphragm, 100, 100*f*
- in elderly, 105–106
- extremity trauma, 103–104
- head injury
 - anatomy and physiology of, 89–90
 - clinical evaluation of, 90–91, 90–91*f*
 - management of, 91
- initial assessment
 - adjunctive studies and definitive care, 89
 - primary survey. *See* Primary survey, trauma
 - secondary survey, 89
- kidneys, 100
 - evaluation of, 642
 - grades of, 644*f*
 - treatment for, 642–643
- liver injury, 98, 98*t*, 99*f*
- lower extremity reconstruction and, 471
- overview and epidemiology of, 87
- pancreas, 99–100
- in pediatrics, 105
- pelvic fractures, 101–102, 101*f*

- penetrating neck trauma, 102–103, 103*f*
 - aerodigestive tract injury, 103
 - spinal cord injury, 103
 - vascular injury, 103
- in penis, 659–660
- in pregnancy, 104–105
- small intestine and mesentery, 100
- in spine, 91–93, 93*t*, 705
 - evaluation of, 706, 706*t*
 - spinal cord injury sequelae, 708
 - spine fractures, 706–708, 707*f*
 - stabilization of, 706
- spleen, 99, 99–100*f*, 99*t*, 337–338
- in testes, 670
- in thoracic cavity, 501–502
- thoracic injury
 - ED thoracotomy, 96
 - life-threatening injuries detected during primary survey, 93–94, 94*f*
 - potentially severe injuries detected during secondary survey, 94–96, 95–98*f*
- in urethra, 665*f*
 - evaluation, 664, 665*f*
 - treatment for, 665
- vascular, 541–543
- Traumatic brain injury (TBI), 63
- Traumatic cerebrospinal fluid leak, 689
- Traumatic subarachnoid hemorrhage, 91*f*
- TRH (thyrotropin-releasing hormone), 292–293
- Trichloroacetic acid (TCA), 476
- Tricuspid valve disease, 491
- Trigeminal nerve examination, 682
- Trigeminal neuralgia, 716–717
- Triiodothyronine (T3), 292
- Trilobar hyperplasia, 637
- Triple test, 283
- “True” inhalation injury, 111
- True lumen, 495
- True papillary carcinoma, 287
- TRUS (transrectal ultrasonography), 369*f*, 639
- TSH (thyroid-stimulating hormone), 292–293, 294
- TTP (thrombotic thrombocytopenic purpura), 340

- Tuberculosis (TB), 698
 - genitourinary, 645
- Tuberculous osteomyelitis, 715
- Tubes and drains
 - gastrointestinal tract tubes, 8
 - respiratory tract tubes, 9
 - surgical drains, 9
 - urinary tract tubes, 9
- Tubular carcinoma, 287
- Tumor-node-metastasis (TNM), 234*t*, 639
- Tumors
 - brain, 693–695*f*
 - primary brain tumors, 695–698, 697*f*
 - secondary (metastatic), 693–694
 - in children, 416–417
 - hepatic tumors, 419
 - nephroblastoma (Wilms' tumor), 417–418, 418*f*
 - neuroblastoma, 417
 - rhabdomyosarcoma, 419
 - teratomas, 418–419, 418*f*
 - in spine, 716*f*
 - primary spine tumors, 713–715
 - secondary (metastatic) extradural tumors, 712–713, 714*f*
 - vascular. *See* Vascular tumors
- Tuning fork tests, 553
- Turf toe, 609–610
- TURP (transurethral prostatectomy), 637–638
- Tutopatch, 433
- Tympanometry, 554, 555*f*

U

- Ulceration of the skin, 521
- Ulcerative colitis, 225–226, 227*f*, 228*t*
 - clinical presentation and evaluation of, 226
 - treatment of, 226–227
- Ulcerative esophagitis, 143
- Ulnar nerve, 452, 455*f*
 - muscles innervated by, 453*f*
- Ultrafiltration, 60
- Ultrasound, 89

- of breast, 283
 - for chronic intestinal ischemia, 528
 - for deep vein thrombosis, 537
 - for erythematous breast, 286
 - for peripheral arterial occlusive disease, 522–523, 522*f*
 - for pyloric stenosis, 410*f*
 - for spleen, 336, 336*f*
 - for testicular cord torsion, 670
- Umbilical hernia
 - clinical presentation and evaluation of, 407
 - pathophysiology of, 407
 - treatment for, 408
- Umbilical hernias, 125
- Undescended testicles, 669
- Unilateral sensorineural hearing loss, 696–697
- Uninhibited neurogenic bladder, 657
- United Network for Organ Sharing (UNOS), 347
- Unruptured berry (saccular) aneurysms, 691
- Upper airway injury, 111
- Ureteral obstruction, 648–649
- Ureteral stones, 647
- Ureteropelvic junction obstruction, 642
- Ureters
 - anatomy of, 648, 648*f*
 - iatrogenic injuries to, 649
 - ureteral obstruction, 648–649
- Urethra
 - anatomy of, 664, 664*f*
 - congenital disorders, 666–668, 667*f*
 - infectious diseases, 668
 - malignant diseases, 665–666
 - trauma in, 664–665, 665*f*
 - urethral strictures, 666, 666*f*
- Urethral carcinoma
 - female, 665–666
 - male, 665
- Urethral stricture
 - bladder catheterization and, 674
- Uric acid stones, 647

- Urinary catheters, 65
- Urinary incontinence
 - evaluation of, 655–656
 - treatment for, 656, 656–657*f*
- Urinary reconstruction, 659
- Urinary stone disease, 646–647, 648*f*
- Urinary tract infection (UTI), 79
 - in children, 421
- Urinary tract tubes, 9
- Uro-jet, 673
- Urodynamics, 649–650
- Uroflow test, 649
- Urology
 - bladder
 - anatomy of, 649
 - catheterization, 673–674, 673–674*f*
 - congenital anomalies, 650–652, 650–652*f*
 - degenerative diseases, 655, 656–657*f*, 658*t*
 - evaluation of, 649–650
 - inflammatory diseases, 654–655, 655*t*
 - malignant diseases, 659
 - trauma in, 653–654, 653–654*f*
 - impotency, 672–673
 - kidneys
 - anatomy of, 641–642, 642*f*
 - blood supply, 642, 643*f*
 - congenital disorders, 643
 - inflammatory diseases, 643–645
 - neoplasms, 645–646, 646*f*
 - physiology of, 642
 - trauma in, 642–643, 644*f*
 - urinary stone disease, 646–647, 648*f*
 - male infertility, 671–672, 671*t*
 - penis
 - acquired disorders, 662–663, 662–663*f*
 - anatomy of, 659, 660*f*
 - circumcision and dorsal slit, 663–664, 663*f*
 - malignant diseases, 660–662, 661*f*
 - trauma in, 659–660
 - prostate

anatomy and physiology, 635, 635–636*f*

benign prostatic hyperplasia, 636–638

malignant diseases, 638–641

prostatitis, 635–636

testes

congenital disorders, 669–670

embryology and anatomy of, 668–669, 668*f*

malignant diseases, 670–671

scrotal infections, 670

trauma in, 670

ureters

anatomy of, 648, 648*f*

iatrogenic injuries to, 649

ureteral obstruction, 648–649

urethra

anatomy of, 664, 664*f*

congenital disorders, 666–668, 667*f*

infectious diseases, 668

malignant diseases, 665–666

trauma in, 664–665, 665*f*

urethral strictures, 666, 666*f*

UTI. *See* Urinary tract infection (UTI)

V

Vacuum-assisted closure device (V.A.C.), 432

VADs (ventricular assist devices), 54

Vaginal process, 132

Vagus nerve

branches of, 168*f*

Valsalva maneuver, 136

Valve replacement prostheses, 491–492, 492*f*, 493*t*

Valvular heart disease, 490

VAP (ventilator-associated pneumonia), 65, 78–79

Vardenafil, 672

Variceal bleeding

cessation of, 326–327

endoscopic therapy for, 327, 330*f*

luminal tamponade, 327, 328*f*

pharmacologic therapy for, 327

prevention of, 328–330, 329*t*, 329*f*

- prognosis of, 230
- transjugular intrahepatic portosystemic shunt, 327–328
- Variceal hemorrhage, 60
- Varicocele, 670, 672
- Varicose veins
 - anatomy of, 539, 540^f
 - incidence of, 539
 - primary varicose veins, 529–540, 541–542^f
- Vascular access devices, 417
- Vascular anatomy, of hand, 459–460, 460^f
- Vascular injuries, 103
- Vascular malformation, 416, 438
- Vascular spine disease
 - epidural hematoma, 712
 - spinal cord AVM and dural arteriovenous fistula, 711–712
 - spinal cord stroke, 712
- Vascular trauma, 541–543
- Vascular tumors, 415–416
 - hemangiomas, 416, 416^f
 - vascular malformations, 416
- Vascularized composite allograft (VCA) transplantation, 363, 436
- Vasculogenic disorders, erectile dysfunction and, 672
- Vasoactive intestinal peptides, 310^t, 311
- Vasodilatory shock, 482
- Vasospastic disorders, 543–544
- VATS (video-assisted thoracoscopic surgery), 501, 508–509
- VCA (vascularized composite allograft) transplantation, 363, 436
- VCUG (voiding cystourethrogram), 650
- Venous disease
 - anatomy of, 534, 535^f
 - chronic venous insufficiency
 - diagnosis of, 540
 - treatment for, 541, 542^f
 - deep vein thrombosis
 - clinical presentation of, 536–537, 537^f
 - diagnosis of, 537, 538^f
 - prophylaxis, 537–538
 - treatment for, 538
 - physiology of, 534–535, 536^f
 - pulmonary embolism

- clinical presentation of, 538, 539*t*
- diagnosis of, 539
- prevention of, 538–539
- treatment for, 539
- superficial vein thrombosis, 535–536
- varicose veins
 - anatomy of, 539, 540*f*
 - incidence of, 539
 - primary varicose veins, 529–540, 541–542*f*
- venous pressure, 536*f*
- Venous drainage, 140, 145*f*, 219
 - of duodenum, 260
 - of pancreas, 260
- Venous thromboembolism (VTE), 9, 42
- Ventilator-associated pneumonia (VAP), 65, 78–79
- Ventral hernias, 125
- Ventral midline hernia, 127
- Ventral pancreatic buds, 257, 258*f*
- Ventricular assist devices (VADs), 54
- Vermiform appendix, 211
- Verruca (wart), 438, 440
- Verrucous carcinoma. *See* Giant condyloma acuminatum
- Vertebral artery with cervical fractures, 708
- Vertebral basilar disease, 534, 534*f*
- Vertebral body, fracture of, 92
- Vertigo, 550, 556, 556*t*
- Vesicoureteral reflux (VUR)
 - clinical evaluation of, 650
 - Glenn-Anderson technique, 650, 651*f*
 - grading of, 650*f*
 - treatment for, 650–651
- Vestibular pathology, 559–560
- Vestibular schwannomas, 696
- Video-assisted thoracoscopic surgery (VATS), 501, 508–509
- VIPomas, 273
- Viral illnesses, 211
- Viral rhinitis, acute, 564
- Virtual reality systems, 121
- Visual injuries, 108
- Vitamin B₁₂ deficiency, 188

Vitamin D, synthesis of, 300, 300*f*
Vitamins, nutrition requirements of, 26
Vitelline duct, 209
Vocal cord
 paralysis, 575, 575*f*
 webs, 573
Voiding cystourethrogram (VCUG), 650
Volume depletion, 15–16
 isotonic vascular, 14
Volume excess, 16
Volvulus of sigmoid colon, 229*f*
Vomiting, 128
Von Langenbeck procedure, 468
Von Recklinghausen syndrome, 378
VTE (venous thromboembolism), 9, 42
VUR. *See* Vesicoureteral reflux (VUR)
V–Y pushback, 468

W

Wagenmann-Froboese syndrome, 312
Warfarin (Coumadin), 491
 for deep vein thrombosis, 538
Wart, 438, 440
Waterhouse-Friderichsen syndrome, 342
WDHA syndrome, 273
Weber test, 682
Weight reduction surgery, 186*t*
Wermer Syndrome. *See* Multiple endocrine neoplasia syndromes type 1 (MEN 1)
Whipple procedure, 270
Wilms' tumor. *See* Nephroblastoma
Wirsung, duct of, 257
Women's Health and Cancer Rights Act, 288
Wounds
 acute wounds, 70
 care, 9
 contaminated, 431
 healing, 427–428, 428–430*f*
 classification of, 427
 phases of, 427, 428*f*
 skin closure, techniques of, 429*f*

- infection, after renal transplantation, 354–355, 355^f
- management, 431–432, 432^t
- reconstruction and tissue defects, 432^f
 - flaps, 435–438, 436–440^f
 - skin grafts, 432–435, 434–435^f
- surgical, classification of, 77^t
- surgical wound failure, 10
- suture material, 429
- tensile strength, 70^f
- types and treatment, 429
 - abrasions, 431
 - avulsions, 431
 - bites, 431
 - contusions, 431
 - lacerations, 430, 430^f
- and wound healing, 70–71
 - factors that affect, 71–72, 71^t
 - management of chronic, 72
 - maturation phase (remodeling), 70
 - phases of, 69, 69^f
 - primary hemostasis, 69
 - proliferative phase, 70
 - substrate (inflammatory) phase, 69–70

Wry neck. *See* Neonatal torticollis

X

- Xanthogranulomatous pyelonephritis (XGP), 644–645
- Xanthoma. *See* Giant cell tumor
- Xenogeneic ADM, 433
- Xenograft (heterograft), 348, 433, 491
- Xeomin, 476
- Xeroform gauze, 122
- XGP (xanthogranulomatous pyelonephritis), 644–645
- Xylocaine, 544

Z

- Z-plasty, 435, 437^f
- Zenapax (daclizumab), 351^t,

353

Zenker's diverticulum, 161, 162*f*

ZES. *See* Zollinger-Ellison syndrome (ZES)

Zinbryta (daclizumab), 351*t*, 353

Zinc supplementation, for hepatic encephalopathy, 331

Zollinger-Ellison syndrome (ZES), 179, 310

 clinical presentation and evaluation, 179

 traditional therapy for, 179–180

Zona fasciculata, 305, 305*t*

Zona glomerulosa, 304–305, 305*t*

Zona reticularis, 305–306, 305*t*

Zortress (everolimus), 351*t*, 352

Zygomatic maxillary complex fractures